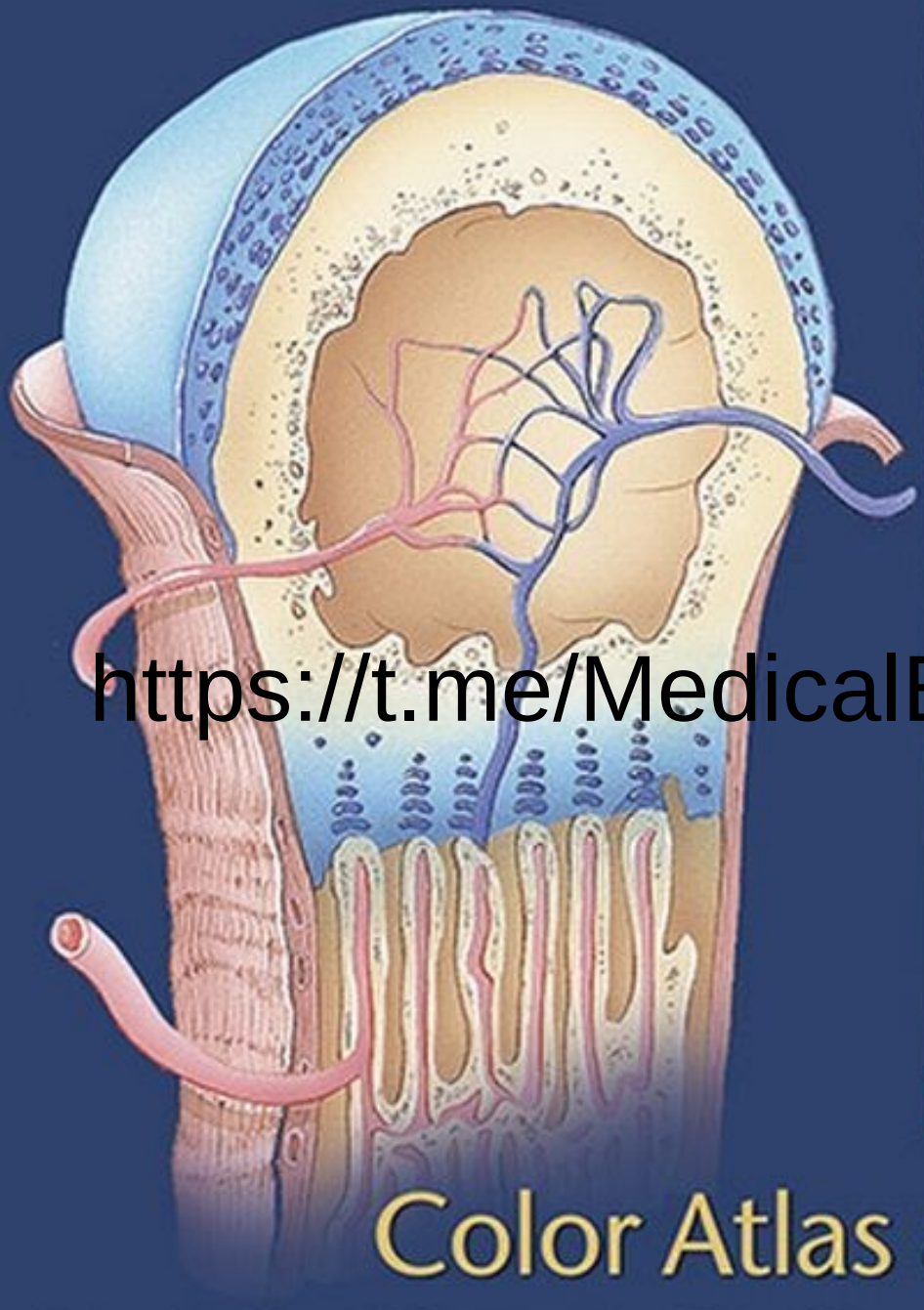

https://t.me/MedicalEbooksLibrary

SEVENTH EDITION

Color Atlas and Text of HISTOLOGY

LESLIE P. GARTNER

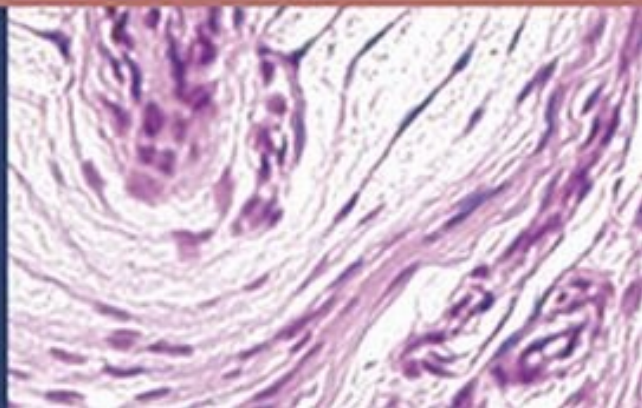

Wolters Kluwer

Color Atlas and Text of

HISTOLOGY

SEVENTH EDITION

https://t.me/MedicalEbooksLibrary

Color Atlas and Text of HISTOLOGY

SEVENTH EDITION

Leslie P. Gartner, PhD
Professor of Anatomy (Retired)
Department of Biomedical Sciences
Baltimore College of Dental Surgery
Dental School
University of Maryland
Baltimore, Maryland

https://t.me/MedicalEbooksLibrary

Wolters Kluwer

Philadelphia • Baltimore • New York • London
Buenos Aires • Hong Kong • Sydney • Tokyo

Acquisitions Editor: Crystal Taylor
Development Editors: Andrea Vosburgh and Kelly Horvath
Editorial Coordinator: Annette Ferran
Editorial Assistant: Brooks Phelps
Marketing Manager: Mike McMahon
Production Project Manager: Bridgett Dougherty
Design Coordinator: Holly McLaughlin
Manufacturing Coordinator: Margie Orzech
Prepress Vendor: SPi Global

7th edition

Copyright © 2018 Wolters Kluwer

Copyright © 2014, 2009, 2006, 2000, 1994, 1990 Lippincott Williams & Wilkins, a Wolters Kluwer business. All rights reserved. This book is protected by copyright. No part of this book may be reproduced or transmitted in any form or by any means, including as photocopies or scanned-in or other electronic copies, or utilized by any information storage and retrieval system without written permission from the copyright owner, except for brief quotations embodied in critical articles and reviews. Materials appearing in this book prepared by individuals as part of their official duties as U.S. government employees are not covered by the above-mentioned copyright. To request permission, please contact Wolters Kluwer at Two Commerce Square, 2001 Market Street, Philadelphia, PA 19103, via email at permissions@lww.com, or via our website at lww.com (products and services).

9 8 7 6 5 4 3 2 1

Printed in China

Translations:
Chinese (Taiwan): Ho-Chi Book Publishing Company
Chinese (Mainland China): Liaoning Education Press/CITIC
Chinese (Simplified Chinese): CITIC/Chemical Industry Press
French: Wolters Kluwer France
Greek: Parissianos
Indonesian: Binarupa Publisher
Italian: Masson Italia; EdiSES
Japanese: Igaku-Shoin; Medical Sciences International (MEDSI)
Korean: E*Public, Co., Ltd
Portuguese: Editora Guanabara Koogan
Russian: Logosphera
Spanish: Editorial Medica Panamericana; Gestora de Derechos Autorales; Libermed Verlag
Turkish: Gunes Bookshops
Vietnamese: Hanoi Medical University

Library of Congress Cataloging-in-Publication Data
Names: Gartner, Leslie P., 1943- author.
Title: Color atlas and text of histology / Leslie P. Gartner.
Description: Seventh edition. | Philadelphia : Wolters Kluwer, [2018] | Includes index.
Identifiers: LCCN 2016058316 | ISBN 9781496346735
Subjects: | MESH: Histology | Atlases
Classification: LCC QM557 | NLM QS 517 | DDC 611/.0180222—dc23 LC record available at https://lccn.loc.gov/2016058316

This work is provided “as is,” and the publisher disclaims any and all warranties, express or implied, including any warranties as to accuracy, comprehensiveness, or currency of the content of this work.

This work is no substitute for individual patient assessment based upon healthcare professionals’ examination of each patient and consideration of, among other things, age, weight, gender, current or prior medical conditions, medication history, laboratory data and other factors unique to the patient. The publisher does not provide medical advice or guidance and this work is merely a reference tool. Healthcare professionals, and not the publisher, are solely responsible for the use of this work including all medical judgments and for any resulting diagnosis and treatments.

Given continuous, rapid advances in medical science and health information, independent professional verification of medical diagnoses, indications, appropriate pharmaceutical selections and dosages, and treatment options should be made and healthcare professionals should consult a variety of sources. When prescribing medication, healthcare professionals are advised to consult the product information sheet (the manufacturer's package insert) accompanying each drug to verify, among other things, conditions of use, warnings and side effects and identify any changes in dosage schedule or contraindications, particularly if the medication to be administered is new, infrequently used or has a narrow therapeutic range. To the maximum extent permitted under applicable law, no responsibility is assumed by the publisher for any injury and/or damage to persons or property, as a matter of products liability, negligence law or otherwise, or from any reference to or use by any person of this work.

LWW.com

To my wife Roseann,
my daughter Jennifer,
and my mother Mary.
LPG

REVIEWERS

Rocky Behniwal
Student
Ross University School of Medicine
Dominica, West Indies

Amber Hale, PhD
Assistant Professor
Department of Biology
McNeese State University
Lake Charles, Louisiana

Wanda Lai
Student
Oakland University William Beaumont School of Medicine
Rochester, Michigan

Lisa M. J. Lee, PhD
Associate Professor
Department of Cell and Developmental Biology
University of Colorado School of Medicine
Aurora, Colorado

Jamie Qualls
Student
Michigan State University College of Osteopathic Medicine
East Lansing, Michigan

Zak Richey
Student
Rosalind University of Medicine and Science
Chicago, Illinois

Dilisha Rodrigopulle
Student

Touro College of Osteopathic Medicine
Middletown, New York

Guy Sovak, PEng, BSc, MSc, PhD
Assistant Professor
Division of Anatomy and Histology
Canadian Memorial Chiropractic College
Toronto, Ontario, Canada

PREFACE TO THE SEVENTH EDITION

I am very pleased to be able to present the seventh edition of *Color Atlas and Text of Histology*, an atlas that has been in continuous use since its first publication as a black and white atlas in 1987. The success of that atlas prompted us to revise it considerably, retake all of the images in full color, change its name, and publish it in 1990 under the title *Color Atlas of Histology*. In the past 27 years, the atlas has undergone many changes. We added color paintings, published a corresponding set of Kodachrome slides, and added more material to the text. The advent of high-resolution digital photography allowed us to reshoot all of the photomicrographs for the fourth edition.

Major changes are introduced in the seventh edition. The most exciting change is that I have completely rewritten, reorganized, and enhanced the textual material and added new tables to such an extent that it can be used not only as an atlas but also as review book to study for course examinations as well as for the USMLE Step 1. Because clinical content is essential to success both in navigating the integrated medical curriculum and in future practice, this atlas continues to feature numerous Clinical Consideration boxes that describe and illustrate relevant pathology. I have also included a new feature in the form of a new appendix, “Tissues that Resemble Each Other,” that compares and contrasts 40 light micrographs of tissues that may easily be mistaken for the other. Probably the second most exciting change that was introduced into this edition is the addition of 124 new light micrographs and 4 new electron micrographs that assist the student in reviewing the histologic images in every chapter but the first. Moreover, the new chapter on Histologic Techniques (Chapter 20) was created from and expands on the sixth-edition appendix.

As in the previous editions, most of the photomicrographs of this atlas are of tissues stained with hematoxylin and eosin. All indicated magnifications in light and electron micrographs are original magnifications. Many of the sections were prepared from plastic-embedded specimens, as noted. Most of the exquisite electron micrographs included in this atlas were kindly provided by my colleagues throughout the world as identified in the legends.

For examination preparation purposes, the online Student Resources for the atlas include over 300 additional photomicrographs with more than 700 interactive questions organized in a fashion to facilitate the student's learning and

review for practical exams. Additionally, I have included approximately 100 USMLE Step 1 format multiple-choice questions, based on photomicrographs created specifically for the questions.

The most dramatic change to the seventh edition, at least to me, is that my coauthor, Dr. James L. Hiatt, decided not to be associated with the writing of this edition of our Atlas. Jim retired from active teaching 20 years ago and decided to make his retirement complete and devote himself to other endeavors. Over the years, Jim and I wrote 24 research articles, 47 abstracts, and, counting new editions, 22 textbooks together. It was a very pleasant and fruitful association, and I sorely miss this long-term professional partnership. Needless to say, our personal friendship remains as strong as ever.

I am grateful to the many faculty members throughout the world who have assigned this atlas to their students, whether in its original English or in one of its translated forms that now counts 12 languages. I have received many compliments and constructive suggestions not only from faculty members but also from students, and I tried to incorporate those ideas into this new edition. One suggestion that I have resisted, however, was to change the order of the chapters. Several faculty members have suggested a number of varied sequences and they all made sense to me. However, I feel partial to and very comfortable with the classical sequence that we adopted so many years ago; it is just as valid and logical an arrangement as all the others that were suggested, and, in the final analysis, I believe that instructors and students may use the chapters of the atlas in a different sequence without harming the coherence of the material.

As with all of my textbooks, the *Color Atlas and Text of Histology* has been written with the student in mind; thus, the material is complete but not esoteric. I wish to help the student learn and enjoy histology, not be overwhelmed by it. Furthermore, this book is designed not only for use in the laboratory but also as preparation for both didactic and practical examinations. Although I have attempted to be accurate and complete, I know that errors and omissions may have escaped my attention. Therefore, I welcome criticisms, suggestions, and comments that could help improve this atlas; please address them to LPG21136@yahoo.com

Leslie P. Gartner

ACKNOWLEDGMENTS

I would like to thank Todd Smith for the rendering of the outstanding full color plates and thumbnail figures, Jerry Gadd for his paintings of blood cells, and my many colleagues who provided me with electron micrographs. I am especially thankful to Dr. Stephen W. Carmichael of the Mayo Medical School for his suggestions concerning the suprarenal medulla and Dr. Cheng Hwee Ming of the University of Malaya Medical School for his comments on the distal tubule of the kidney. Additionally, I am grateful to my good friends at Wolters Kluwer, including my always cheerful, and exceptionally helpful Acquisitions Editor, Crystal Taylor, who saw the book through the Publications Committee and even acted as my Development Editor for the first few months of the writing; my Development Editor Greg Nicholl, who was very helpful in initiating the process of this edition; my current Development Editor, who replaced Greg (after he moved to a new department at Wolters Kluwer), Andrea Vosburgh; my Editorial Coordinator, Annette Ferran, who was responsible for overseeing the production of this title; and my most wonderful Freelance Editor, Kelly Horvath, who made sure that all the “i's” were dotted and all the “t's” were crossed.

Finally, I wish to thank my family again for encouraging me during the preparation of this work. Their support always makes the labor an achievement.

ROME

Although it has been stated that writing is a lonely profession, I have been very fortunate in having the company of my faithful Airedale Terrier, Skye, who, as is evident in the accompanying photograph, kept me company as I was sitting at my computer.

CONTENTS

Reviewers

Preface

Acknowledgments

CHAPTER 1
THE CELL

GRAPHIC
1-1 The Cell
1-2 The Organelles
1-3 Membranes and Membrane Trafficking
1-4 Protein Synthesis and Exocytosis

PLATE
1-1 Typical Cell
1-2 Cell Organelles and Inclusions
1-3 Cell Surface Modifications
1-4 Mitosis, Light and Electron Microscopy
1-5 Typical Cell, Electron Microscopy
1-6 Nucleus and Cytoplasm, Electron Microscopy
1-7 Nucleus and Cytoplasm, Electron Microscopy
1-8 Golgi Apparatus, Electron Microscopy
1-9 Mitochondria, Electron Microscopy

CHAPTER 2
EPITHELIUM AND GLANDS

GRAPHIC
2-1 Junctional Complex

2-2 Salivary Gland

PLATE

2-1 Simple Epithelia and Pseudostratified Epithelium

2-2 Stratified Epithelia and Transitional Epithelium

2-3 Pseudostratified Ciliated Columnar Epithelium, Electron Microscopy

2-4 Epithelial Junctions, Electron Microscopy

2-5 Glands

2-6 Glands

REVIEW PLATE 2–1

CHAPTER 3

CONNECTIVE TISSUE

GRAPHIC

3-1 Collagen

3-2 Connective Tissue Cells

PLATE

3-1 Embryonic and Connective Tissue Proper I

3-2 Connective Tissue Proper II

3-3 Connective Tissue Proper III

3-4 Fibroblasts and Collagen, Electron Microscopy

3-5 Mast Cell, Electron Microscopy

3-6 Mast Cell Degranulation, Electron Microscopy

3-7 Developing Fat Cell, Electron Microscopy

REVIEW PLATE 3–1

REVIEW PLATE 3–2

CHAPTER 4

CARTILAGE AND BONE

GRAPHIC

4-1 Compact Bone

4-2 Endochondral Bone Formation

PLATE

4-1 Embryonic and Hyaline Cartilages
4-2 Elastic and Fibrocartilages
4-3 Compact Bone
4-4 Compact Bone and Intramembranous Ossification
4-5 Endochondral Ossification
4-6 Endochondral Ossification
4-7 Hyaline Cartilage, Electron Microscopy
4-8 Osteoblasts, Electron Microscopy
4-9 Osteoclast, Electron Microscopy
REVIEW PLATE 4–1
REVIEW PLATE 4–2

CHAPTER 5
BLOOD AND HEMOPOIESIS

PLATE

5-1 Circulating Blood
5-2 Circulating Blood (Drawing)
5-3 Blood and Hemopoiesis
5-4 Bone Marrow and Circulating Blood
5-5 Erythropoiesis
5-6 Granulocytopoiesis
REVIEW PLATE 5–1
REVIEW PLATE 5–2

CHAPTER 6
MUSCLE

GRAPHIC

6-1 Molecular Structure of Skeletal Muscle
6-2 Types of Muscle

PLATE

6-1 Skeletal Muscle

6-2 Skeletal Muscle, Electron Microscopy
6-3 Myoneural Junction, Light and Electron Microscopy
6-4 Myoneural Junction, Scanning Electron Microscopy
6-5 Muscle Spindle, Light and Electron Microscopy
6-6 Smooth Muscle
6-7 Smooth Muscle, Electron Microscopy
6-8 Cardiac Muscle
6-9 Cardiac Muscle, Electron Microscopy
REVIEW PLATE 6–1
REVIEW PLATE 6–2
REVIEW PLATE 6–3

CHAPTER 7
NERVOUS TISSUE

GRAPHIC
7-1 Spinal Nerve Morphology
7-2 Neurons and Myoneural Junctions

PLATE
7-1 Spinal Cord
7-2 Cerebellum, Synapse, Electron Microscopy
7-3 Cerebrum, Neuroglial Cells
7-4 Sympathetic Ganglia, Sensory Ganglia
7-5 Peripheral Nerve, Choroid Plexus
7-6 Peripheral Nerve, Electron Microscopy
7-7 Neuron Cell Body, Electron Microscopy
REVIEW PLATE 7–1
REVIEW PLATE 7–2

CHAPTER 8
CIRCULATORY SYSTEM

GRAPHIC
8-1 Artery and Vein

8-2 Capillary Types

PLATE

8-1 Elastic Artery

8-2 Muscular Artery, Vein

8-3 Arterioles, Venules, Capillaries, Lymph Vessels

8-4 Heart

8-5 Capillary, Electron Microscopy

8-6 Freeze Etch, Fenestrated Capillary, Electron Microscopy

REVIEW PLATE 8–1

REVIEW PLATE 8–2

CHAPTER 9

LYMPHOID TISSUE

GRAPHIC

9-1 Lymphoid Tissue

9-2 Lymph Node, Thymus, and Spleen

9-3 B Memory and Plasma Cell Formation

9-4 Cytotoxic T-Cell Activation and Killing of Virally Transformed Cells

9-5 Macrophage Activation by T_H1 Cells

PLATE

9-1 Lymphatic Infiltration, Lymphatic Nodule

9-2 Lymph Node

9-3 Lymph Node, Tonsils

9-4 Lymph Node, Electron Microscopy (EM)

9-5 Thymus

9-6 Spleen

REVIEW PLATE 9–1

REVIEW PLATE 9–2

CHAPTER 10

ENDOCRINE SYSTEM

GRAPHIC

10-1 Pituitary Gland and Its Hormones

10-2 Endocrine Glands

10-3 Sympathetic Innervation of the Viscera and the Medulla of the Suprarenal Gland

PLATE

10-1 Pituitary Gland

10-2 Pituitary Gland

10-3 Thyroid Gland, Parathyroid Gland

10-4 Suprarenal Gland

10-5 Suprarenal Gland, Pineal Body

10-6 Pituitary Gland, Electron Microscopy

10-7 Pituitary Gland, Electron Microscopy

REVIEW PLATE 10–1

REVIEW PLATE 10–2

CHAPTER 11

INTEGUMENT

GRAPHIC

11-1 Skin and Its Derivatives

11-2 Hair, Sweat Glands, and Sebaceous Glands

PLATE

11-1 Thick Skin

11-2 Thin Skin

11-3 Hair Follicles and Associated Structures, Sweat Glands

11-4 Nail, Pacinian and Meissner's Corpuscles

11-5 Sweat Gland, Electron Microscopy

REVIEW PLATE 11–1

REVIEW PLATE 11–2

CHAPTER 12

RESPIRATORY SYSTEM

GRAPHIC

12-1 Conducting Portion of Respiratory System

12-2 Respiratory Portion of Respiratory System

PLATE

12-1 Olfactory Mucosa, Larynx

12-2 Trachea

12-3 Respiratory Epithelium and Cilia, Electron Microscopy

12-4 Bronchi, Bronchioles

12-5 Lung Tissue

12-6 Blood–Air Barrier, Electron Microscopy

REVIEW PLATE 12–1

REVIEW PLATE 12–2

CHAPTER 13

DIGESTIVE SYSTEM I

GRAPHIC

13-1 Tooth and Tooth Development

13-2 Tongue and Taste Bud

PLATE

13-1 Lip

13-2 Tooth and Pulp

13-3 Periodontal Ligament and Gingiva

13-4 Tooth Development

13-5 Tongue

13-6 Tongue and Palate

13-7 Teeth and Nasal Aspect of the Hard Palate

13-8 Teeth Scanning Electron Micrograph of Enamel

13-9 Teeth Scanning Electron Micrograph of Dentin

REVIEW PLATE 13–1

REVIEW PLATE 13–2

CHAPTER 14

DIGESTIVE SYSTEM II

GRAPHIC

14-1 Stomach and Small Intestine

14-2 Large Intestine

PLATE

14-1 Esophagus

14-2 Stomach

14-3 Stomach

14-4 Duodenum

14-5 Jejunum, Ileum

14-6 Colon, Appendix

14-7 Colon, Electron Microscopy

14-8 Colon, Scanning Electron Microscopy

REVIEW PLATE 14–1

REVIEW PLATE 14–2

CHAPTER 15

DIGESTIVE SYSTEM III

GRAPHIC

15-1 Pancreas

15-2 Liver

PLATE

15-1 Salivary Glands

15-2 Pancreas

15-3 Liver

15-4 Liver, Gallbladder

15-5 Salivary Gland, Electron Microscopy

15-6 Liver, Electron Microscopy

15-7 Islet of Langerhans, Electron Microscopy

REVIEW PLATE 15–1

REVIEW PLATE 15–2

CHAPTER 16
URINARY SYSTEM
GRAPHIC
16-1 Uriniferous Tubules
16-2 Renal Corpuscle
PLATE
16-1 Kidney, Survey and General Morphology
16-2 Renal Cortex
16-3 Glomerulus, Scanning Electron Microscopy
16-4 Renal Corpuscle, Electron Microscopy
16-5 Renal Medulla
16-6 Ureter and Urinary Bladder
REVIEW PLATE 16–1
REVIEW PLATE 16–2

CHAPTER 17
FEMALE REPRODUCTIVE SYSTEM
GRAPHIC
17-1 Female Reproductive System
17-2 Placenta and Hormonal Cycle
PLATE
17-1 Ovary
17-2 Ovary and Corpus Luteum
17-3 Ovary and Oviduct
17-4 Oviduct, Light and Electron Microscopy
17-5 Uterus
17-6 Uterus
17-7 Placenta and Vagina
17-8 Mammary Gland
REVIEW PLATE 17–1
REVIEW PLATE 17–2

CHAPTER 18
MALE REPRODUCTIVE SYSTEM
GRAPHIC
18-1 Male Reproductive System
18-2 Spermiogenesis
PLATE
18-1 Testis
18-2 Testis and Epididymis
18-3 Epididymis, Ductus Deferens, and Seminal Vesicle
18-4 Prostate, Penis, and Urethra
18-5 Epididymis, Electron Microscopy
REVIEW PLATE 18–1
REVIEW PLATE 18–2

CHAPTER 19
SPECIAL SENSES
GRAPHIC
19-1 Eye
19-2 Ear
PLATE
19-1 Eye, Cornea, Sclera, Iris, and Ciliary Body
19-2 Retina, Light, and Scanning Electron Microscopy
19-3 Fovea, Lens, Eyelid, and Lacrimal Glands
19-4 Inner Ear
19-5 Cochlea
19-6 Spiral Organ of Corti
REVIEW PLATE 19–1

CHAPTER 20
HISTOLOGICAL TECHNIQUES

Appendix

TISSUES THAT RESEMBLE EACH OTHER

Index

CHAPTER 1

THE CELL

CHAPTER OUTLINE

GRAPHICS

Graphic 1-1	The Cell p. 12
Graphic 1-2	The Organelles p. 13
Graphic 1-3	Membranes and Membrane Trafficking p. 14
Graphic 1-4	Protein Synthesis and Exocytosis p. 15

TABLES

Table 1-1	Functions and Examples of Heterotrimeric G Proteins p. 2
Table 1-2	Ribosome Composition p. 3
Table 1-3	Major Intermediate Filaments p. 4
Table 1-4	Stages of Mitosis p. 6

PLATES

Plate 1-1	Typical Cell p. 16
Figure 1	Cells
Figure 2	Cells
Figure 3	Cells
Figure 4	Cells
Plate 1-2	Cell Organelles and Inclusions p. 18
Figure 1	Nucleus and Nissl bodies of motoneurons. Spinal cord. Human
Figure 2	Secretory products. Mast cell
Figure 3	Zymogen granules. Pancreas
Figure 4	Mucous secretory products. Goblet cells
Plate 1-3	Cell Surface Modifications p. 20
Figure 1	Brush border. Small intestines
Figure 2	Cilia. Oviduct
Figure 3	Stereocilia. Epididymis
Figure 4	Intercellular bridges. Skin
Plate 1-4	Mitosis, Light and Electron Microscopy (EM) p. 22
Figure 1	Mitosis. Whitefish blastula
Figure 2	Mitosis. Whitefish blastula
Figure 3	Mitosis. Mouse (EM)
Plate 1-5	Typical Cell, Electron Microscopy (EM) p. 24
Figure 1	Typical cell. Pituitary (EM)
Plate 1-6	Nucleus and Cytoplasm, Electron Microscopy (EM) p. 26
Figure 1	Nucleus and cytoplasm. Liver (EM)
Plate 1-7	Nucleus and Cytoplasm, Electron Microscopy (EM) p. 28
Figure 1	Nucleus and cytoplasm. Liver (EM)
Plate 1-8	Golgi Apparatus, Electron Microscopy (EM) p. 30
Figure 1	Golgi apparatus (EM)
Plate 1-9	Mitochondria, Electron Microscopy. Kidney (EM) p. 32
Figure 1	Mitochondria (EM)

The basic living unit of the human body is the cell, which functions in executing all of the activities that the body requires for its survival. Although there are more than 200 different cell types, most cells possess common features that permit them to perform their varied responsibilities. The living component of the cell is the **protoplasm**, which is subdivided into the **cytoplasm** and the **nucleoplasm** (see Graphics 1-1 and 1-2). The protoplasm also contains

nonliving materials, such as crystals and pigment.

Cytoplasm

Cells possess a number of distinct organelles, many of which are formed from membranes that are similar but not identical to the biochemical composition of the plasmalemma. The other organelles will be discussed after an introduction to the cell membrane.

Cell Membrane

The **cell membrane** (**plasmalemma**, **plasma membrane**), a phospholipid bilayer, is not only the external boundary of the cell but also provides a selective barrier between the cell and the outside world. Embedded in this phospholipid bilayer are **integral** and **peripheral proteins** and **cholesterol**, which permit it to function

- in cell–cell recognition,
- in endocytosis and exocytosis,
- as a receptor site for signaling molecules (e.g., G proteins; [see Table 1-1]), and
- as an initiator and controller of the secondary messenger system.

Table 1-1 Functions and Examples of Heterotrimeric G Proteins

Type	Function	Examples
G_s	Activates adenylate cyclase, leading to formation of cAMP thus activating protein kinases	Binding of epinephrine to β-adrenergic receptors increases cAMP levels in cytosol
G_i	Inhibits adenylate cyclase, preventing formation of cAMP, thereby protein kinases are not activated	Binding of epinephrine to α_2-adrenergic receptors decreases cAMP levels in cytosol
G_q	Activates phospholipase C, leading to formation of inositol trisphosphate and diacylglycerol, permitting the entry of calcium into the cell that activates protein kinase C	Binding of antigen to membrane-bound IgE causes the release of histamine (and other preformed agents) by mast cells
G_o	Opens K^+ channels, allowing potassium to enter the cell and closes Ca^{2+} channels thereby calcium movement in or out of the cell is inhibited	Inducing contraction of smooth muscle
G_{olf}	Activates adenylate cyclase in olfactory neurons, which open cAMP-gated sodium channels	Binding of odorant to G protein–linked receptors initiates generation of nerve impulse
G_t	Activates cGMP phosphodiesterase in rod cell membranes, leading to hydrolysis of cGMP resulting in the hyperpolarization of the rod cell plasmalemma	Photon activation of rhodopsin causing rod cells to fire
$G_{12/13}$	Activates Rho family of GTPases, which control the formation of actin and the regulation of the cytoskeleton	Facilitating cellular migration

cAMP, cyclic adenosine monophosphate; cGMP, cyclic guanosine monophosphate; IgE, immunoglobulin E.

Materials may enter the cell by three types of **endocytoses**, such as

- **pinocytosis** (nonspecific uptake of molecules in an aqueous solution),
- **receptor-mediated endocytosis** (specific uptake of substances such as low-density lipoproteins), and
- **phagocytosis** (uptake of particulate matter).

The cell's secretory products (**secretions**) may leave the cell by two types of **exocytoses**: **constitutive** or **regulated secretion**.

- **Constitutive secretion**, using non–clathrin-coated vesicles, is the default pathway that does not require an extracellular signal for release, and thus, the secretory product (e.g., procollagen) leaves the cell in a continuous fashion.
- **Regulated secretion** requires the presence of clathrin-coated storage vesicles whose contents (e.g., pancreatic enzymes) are released only after the initiation of an extracellular signaling process. Endocytosis and exocytosis are discussed in Graphics 1-3 and 1-4 in more detail.

Mitochondria

Mitochondria are composed of an outer and an inner membrane with an intervening compartment between them known as the **intermembrane space**

(see Graphics 1-1 and 1-2). The inner membrane is folded to form flat (or tubular in steroid-manufacturing cells) shelf-like structures known as **cristae** and encloses a viscous fluid-filled space known as the **matrix space**. Mitochondria

- function in the **generation of ATP**, utilizing a chemiosmotic coupling mechanism that employs a specific sequence of enzyme complexes and proton translocator systems (**electron transport chain** and the ATP synthase–containing **elementary particles**) embedded in their cristae;
- generate heat in brown fat instead of producing ATP;
- also assist in the **synthesis** of certain **lipids** and **proteins;** they possess the enzymes of the **TCA cycle**, **circular DNA** molecules, and matrix granules in their matrix space; and
- increase in number by undergoing **binary fission.**

Ribosomes

Ribosomes are small, bipartite, nonmembranous organelles that exist as individual particles that do not coalesce with each other until protein synthesis begins. The two subunits are of unequal size and constitution. The large subunit is 60S, and the small subunit is 40S in size (see Table 1-2). Each subunit is composed of proteins and r-RNA, and together, they function as an interactive "workbench" that not only provides a surface upon which protein synthesis occurs but also acts as a catalyst that facilitates the synthesis of proteins.

Table 1-2 Ribosome Composition

Subunit	Size	Number of Proteins	Types of rRNA
Large	60S	49	5S 5.8S 28S
Small	40S	33	18S

rRNA, ribosomal ribonucleic acid; S, Svedberg unit.

Endoplasmic Reticulum

The **endoplasmic reticulum** is composed of tubules, sacs, and flat sheets of

membranes that occupy much of the intracellular space (see Graphic 1-2). There are two types of endoplasmic reticula: smooth and rough.

- **The smooth endoplasmic reticulum** (**SER**) functions in the synthesis of **cholesterols** and **lipids** as well as in the **detoxification** of certain drugs and toxins (such as barbiturates and alcohol). Additionally, in skeletal muscle cells, this organelle is specialized to sequester and release calcium ions and thus regulate muscle contraction and relaxation.
- The **rough endoplasmic reticulum** (**RER**), whose cytoplasmic surface possesses receptor molecules for ribosomes and signal recognition particles (known as **ribophorins** and **docking proteins**, respectively), is continuous with the outer nuclear membrane. The RER functions in the **synthesis** and **modification of proteins** that are to be **packaged**, as well as in the synthesis of membrane lipids and proteins. Protein synthesis is discussed in the "Histophysiology" section in more detail.

Golgi Apparatus, *cis*-Golgi Network, and *trans*-Golgi Network

The **Golgi apparatus** (**complex**) is composed of a specifically oriented cluster of vesicles, tubules, and flattened membrane-bounded cisternae.

- Each Golgi complex has a convex entry face, known as the ***cis* face**, and a concave exit face, known as the ***trans* face**.
- The *cis* face is closer to the nucleus, and the *trans* face is oriented toward the cell membrane.
- Between the *cis* face and the *trans* face are several intermediate cisternae, known as the **medial face** (see Graphics 1-2, 1-3, and 1-4).

The Golgi complex not only **packages** but also **modifies** macromolecules synthesized on the surface of the RER.

- Newly synthesized proteins pass from the RER to the **vesicular-tubular cluster** (**VTC**, formerly referred to as the ERGIC) by COPII-coated **transfer vesicles**, whose outer membrane has the protein coatomer II (COPII-coated vesicles).
- From there, they pass to the *cis*-Golgi network, probably via COPI-coated (coatomer I) vesicles.
- The proteins continue to travel to the *cis*, medial, and *trans* faces of the

Golgi apparatus by non–clathrin-coated **vesicles** (or, according to some authors, via cisternal maturation).

- Lysosomal oligosaccharides are phosphorylated in the VTC and/or in the *cis* face.
- Mannose groups are removed and other sugar residues are added in the medial face.
- The addition of galactose and sialic acid (**terminal glycosylation**) as well as the sulfation and phosphorylation of selected residues occur in the *trans* face.

Sorting and the final **packaging** of the macromolecules are the responsibility of the *trans*-**Golgi network** (TGN). It should be noted that material can travel through the Golgi complex in an **anterograde fashion**, as just described, as well as in a **retrograde fashion**, which occurs in situations such as when escaped proteins that are residents of the RER or of a particular Golgi face must be returned to their compartments of origin.

Endosomes

Endosomes are intermediate compartments within the cell, utilized in the destruction of endocytosed, phagocytosed, or autophagocytosed materials as well as in the formation of lysosomes. Endosomes

- possess **proton pumps** in their membranes, which pump H^+ into the endosome, thus acidifying the interior of this compartment, and
- are intermediate stages in the formation of lysosomes.

Lysosomes

Lysosomes are formed by the utilization of **late endosomes** as an intermediary compartment.

- Both lysosomal membranes and lysosomal enzymes are packaged in the TGN.
- They are delivered in separate **clathrin-coated vesicles** to late endosomes, forming **endolysosomes**, which then mature to become **lysosomes**.

These membrane-bounded vesicles whose proton pumps are responsible for their very acidic interior (pH 5.0) contain various **hydrolytic enzymes** that

function in **intracellular digestion**. They degrade certain macromolecules as well as phagocytosed particulate matter (**phagolysosomes**) and autophagocytosed material (**autophagolysosomes**).

Peroxisomes

Peroxisomes are membrane-bounded organelles housing **oxidative enzymes** such as **urate oxidase**, **D-amino acid oxidase**, and **catalase**.

- These organelles function in the formation of free radicals (e.g., superoxides), which destroy various substances.
- They protect the cell by degrading hydrogen peroxide by catalase.
- They also function in **detoxification** of certain toxins and in elongation of some fatty acids during **lipid synthesis**.

Most of the proteins intended for inclusion into peroxisomes are synthesized in the cytosol rather than on the RER. All peroxisomes are formed by **fission** from preexisting peroxisomes.

Proteasomes

Proteasomes are small, barrel-shaped organelles that function in the degradation of cytosolic proteins. There are two types of proteasomes, the **larger 26S** and the **smaller 20S**. The process of cytosolic proteolysis is highly regulated, and the candidate protein must be tagged by several **ubiquitin** molecules before it is permitted to be destroyed by the 26S proteasome system. The 20S proteasome degrades proteins that are **oxidized** by reactive oxygen species to form protein carbonyls.

Cytoskeleton

The **cytoskeleton** is composed of a filamentous array of proteins that act not only as the structural framework of the cell but also to **transport** material within it from one region of the cell to another and to provide it with the capability of **motion** and cell division. Components of the cytoskeleton include

- **microtubules** (consisting of α- and β-tubulins arranged in 13 protofilaments);
- **thin** (actin) **filaments** (also known as **microfilaments**) that function in the

movement of cells from one place to another as well as in the movement of regions in the cell with respect to itself;

- **intermediate filaments** (Table 1-3) that are thicker than thin filaments and thinner than thick filaments and function in providing a structural framework to the cell and resisting mechanical stress placed on cells; and
- **thick filaments** (included here although not traditionally considered to be a part of the cytoskeleton) composed of myosin that interact with thin filaments to facilitate cell movement either along a surface or movement of cellular regions with respect to the cell.

Table 1-3 Major Intermediate Filaments

Type	Location	Function
Keratin	Epithelial cells Cells of hair and nails	Support; tension bearing; withstands stretching; associated with desmosomes, hemidesmosomes, and tonofilaments; immunological marker for epithelial tumors
Vimentin	Mesenchymal cells, chondroblasts, fibroblasts, endothelial cells	Structural support, forms cage-like structure around nucleus; immunological marker for mesenchymal cell tumors
Desmin and vimentin	Muscle: skeletal, smooth, cardiac	Link myofibrils to myofilaments; desmin is an immunological marker for tumors arising in muscle
GFAP and vimentin	Astrocytes, oligodendrocytes, Schwann cells, and neurons	Support; GFAP is an immunological marker for glial tumors
Neurofilaments	Neurons	Support of axons and dendrites; immunological marker for neurological tumors
Lamins A, B, and C	Line nuclear envelopes of all cells	Organize and assemble nuclear envelope; maintain organization of nuclear chromatin

GFAP, glial fibrillar acidic protein.

Microtubules are also associated with **microtubule-associated proteins** (MAPs), which permit organelles, vesicles, and other components of the cytoskeleton to bind to microtubules.

- Most microtubules originate from **the microtubule-organizing center** (MTOC) of the cell, located in the vicinity of the Golgi apparatus.
- These elements of the cytoskeleton are pathways for intracellular translocation of organelles and vesicles, and, during cell division, they drag chromosomes into their proper locations.
- Two important MAPs, **kinesin** and **dynein**, are motor proteins that facilitate anterograde and retrograde intracellular vesicular and organelle movement, respectively.
- The **axoneme** of cilia and flagella, as well as a framework of centrioles, are

formed mostly of microtubules.

Inclusions

Cytoplasmic **inclusions**, such as **lipids**, **glycogen**, **secretory granules**, and **pigments**, are also consistent constituents of the cytoplasm. Many of these inclusions are transitory in nature, although some pigments, for example, **lipofuscin**, are permanent residents of certain cells.

Nucleus

The **nucleus** is enclosed by the **nuclear envelope**, composed of an **inner** and an **outer nuclear membrane** with an intervening **perinuclear cistern** (see Graphic 1-2). The outer nuclear membrane is studded with **ribosomes** and is continuous, in places, with the RER.

- In some areas, the inner and outer membranes fuse with each other, forming circular profiles, known as **nuclear pores** that permit communication between the nucleoplasm and the cytoplasm.
- These perforations of the nuclear envelope are guarded by protein assemblies, which, together with the perforations, are known as **nuclear pore complexes**, providing regulated passageways for the transport of materials in and out of the nucleus.

The nuclear pore complex is arranged in an array of three ring-like complexes arranged in three layers where each layer is composed of eight subunits.

- The outermost ring, known as the **cytoplasmic ring**, sits on the cytoplasmic surface of the nuclear pore.
- The **middle ring** occupies the perimeter of the nuclear pore.
- The innermost ring, or **nucleoplasmic ring** (**nuclear ring**), sits on the nuclear aspect of the nuclear pore.

As material passes through the nuclear pore complex either into or out of the nucleus, the lumen of the middle ring appears to be almost completely filled by the substance being transported. The middle ring is believed to be a type of gated channel that selectively permits the passage of materials by a **receptor-mediated transport**.

The nucleus houses **chromosomes**, the DNA molecule that is wrapped

around proteins known as **histones**. Both **mRNA** (the template for protein synthesis) and **tRNA** (that ferry amino acids to the correct position on the mRNA during protein synthesis) are synthesized in the nucleus by **RNA polymerase II** and **RNA polymerase III**, respectively, whereas **rRNA** is transcribed in the region of the nucleus known as the **nucleolus** by **RNA polymerase I**. There are a number of other types of RNA that are produced in the nucleus (each possessing various types of regulatory functions), such as

- **miRNA** (micro RNA),
- **lncRNA** (long intragenic noncoding RNA), and
- **piRNA** (Piwi-interacting RNA).

The **nucleolus**, a heavily stained region of the nucleus, has no membrane surrounding it, and it is the site of assembly of ribosomal proteins and rRNA into the small and large subunits of **ribosomes**. These ribosomal subunits enter the cytosol individually. Although the nucleolus used to be described as possessing four regions, *fibrillar center*, *pars fibrosa*, *pars granulosa*, and the *nucleolar matrix*, these regions are no longer believed to have major functional significance.

Cell Cycle

The **cell cycle** is governed by the cell cycle control system, which not only ensures the occurrence of the correct sequence of events in a timely fashion but also monitors and controls them. The cell cycle is subdivided into four phases: G_1, S, G_2, and M.

- During the presynthetic phase, $\mathbf{G_1}$, the cell increases its size and organelle content.
- During the **S phase**, DNA (plus histone and other chromosome-associated proteins) synthesis and centriole replication occur.
- During $\mathbf{G_2}$, ATP is accumulated, centriole replication is completed, and tubulin is accumulated for spindle formation. G_1, S, and G_2 are also referred to as **interphase**.
- **M** represents **mitosis**, which is subdivided into prophase, prometaphase, metaphase, anaphase, and telophase (Table 1-4). The result is the division of the cell and its genetic material into two identical daughter cells.

The sequence of events in the cell cycle is controlled by a number of trigger

proteins known as **cyclins**. It is these cyclins and their interactions with a group of enzymes known as **cyclin-dependent kinases** that determine when a cell may progress from one phase to the next.

Table 1-4 Stages of Mitosis

Stage	DNA Content	Identifying Characteristics
Prophase	DNA content doubles in the S phase of interphase (4n); also centrioles replicate.	Nuclear envelope begins to disappear, and the nucleolus disappears. Chromosomes have been replicated, and each chromosome is composed of two sister chromatids attached to each other at centromere. Centrioles migrate to opposite poles where they act as microtubule organizing centers and give rise to spindle fibers and astral rays.
Prometaphase	DNA complement is 4n.	Nuclear envelope disappears. Kinetochores, additional microtubule-organizing centers, develop at centromeres, and kinetochore microtubules form
Metaphase	DNA complement is 4n.	Chromosomes align at the equatorial plate of the mitotic spindle.
Anaphase	DNA complement is 4n.	Sister chromatids separate at centromere and each chromatid migrates to an opposite pole of the cell along the microtubule, a process known as karyokinesis. In late anaphase, a cleavage furrow begins to form.
Telophase	Each new daughter cell contains a single complement of DNA (2n).	Deepening of the cleavage furrow restricts the continuity between the two developing daughter cells forming the midbody. The two daughter cells separate from each other, a process known as cytokinesis. Nuclear envelope reforms, nucleoli reappear, chromosomes disperse forming new interphase nucleus in each daughter cell.

Histophysiology

I. MEMBRANES AND MEMBRANE TRAFFICKING

The fluidity of the plasmalemma is an important factor in the processes of membrane synthesis, endocytosis, exocytosis, and **membrane trafficking** (see Graphic 1-3)—conserving the membrane as it is transferred through the various cellular compartments. The degree of fluidity is influenced directly by temperature and the degree of unsaturation of the fatty acyl tails of the membrane phospholipids and is influenced indirectly by the amount of cholesterol present.

Ions and other hydrophilic molecules are incapable of passing across the lipid bilayer; however, small nonpolar molecules, such as oxygen and carbon dioxide, as well as uncharged polar molecules, such as water and glycerol, all diffuse rapidly across the lipid bilayer. Specialized multipass integral proteins

known as **membrane transport proteins** function in the transfer of substances across the plasmalemma. Transport across the cell membrane may be **passive** down an ionic or concentration gradient (**simple diffusion** or **facilitated diffusion** via ion channel or carrier proteins; no energy required) or **active**, utilizing a carrier protein, where energy is required, because the movement is usually against a concentration or electric gradient. **Ion channel** proteins possess an aqueous pore and may be **ungated** or **gated**. The former are always open, whereas gated ion channels require the presence of a stimulus (alteration in voltage, mechanical stimulus, presence of a ligand, G protein, neurotransmitter substance, etc.) that opens the gate.

Signaling molecules are either hydrophobic (lipid soluble) or hydrophilic and are used for cell-to-cell communication. Lipid-soluble molecules diffuse through the cell membrane to activate **intracellular messenger systems** by binding to receptor molecules located in either the cytoplasm or the nucleus. Hydrophilic signaling molecules initiate a specific sequence of responses by binding to **receptors** (integral proteins) embedded in the cell membrane.

Carrier proteins, unlike ion channels, can permit the passage of molecules with or without the expenditure of energy. If the material is to be transported against a concentration gradient, then carrier proteins can utilize ATP-driven methods or sodium ion concentration differentials to achieve the desired movement. Unlike ion channels, the material(s) to be transported bind to the internal aspect of the carrier protein. The material may be transported individually (**uniport**) or in concert with another molecule (coupled transport), and the two substances may travel in the same direction (**symport**) or in the opposite directions (**antiport**).

Endocytosis is the process of taking fluid and/or larger molecules into the cell by the invagination of the cell membrane and the subsequent formation of intracellular endocytic vesicles. The size of the endocytic vesicles, determined by the material to be engulfed, discriminates two types of endocytosis, namely, **pinocytosis** (“cell drinking”), involving small vesicles (<150 nm in diameter), and **phagocytosis** (“cellular eating”), involving larger vesicles, **phagosomes** (usually >250 nm in diameter). Receptors permit the endocytosis of a much greater concentration of ligands than would be possible without receptors. This process is referred to as **receptor-mediated endocytosis** and involves the formation of a **clathrin-coated endocytic vesicle**, which, once within the cell, sheds its clathrin coat and fuses with an **early endosome**. The receptors and ligands are uncoupled in this compartment, permitting the receptors to be transported to a system of tubular vesicles, the recycling endosome, from which the receptors are recycled to the cell membrane. The ligands, left in the **early**

endosome (pH 6), are ferried to **late endosomes** (pH 5.5), deeper in the cytoplasm. Two groups of clathrin-coated vesicles derived from the TGN ferry lysosomal enzymes and lysosomal membranes (containing additional ATP-energized **proton pumps**) to the late endosome, forming an **endolysosome** (or **lysosome**). The newly delivered proton pumps further decrease the pH of the endolysosomal interior (to a pH of 5.0). Hydrolytic enzymes of the lysosome degrade the ligand, releasing the usable substances for use by the cell. The indigestible remnants of the ligand may remain enclosed within special vesicles known as **residual bodies**, located in the cytoplasm. The lysosomal membrane maintains its integrity possibly because the luminal aspects of the membrane proteins are glycosylated to a much greater extent than those of other membranes, thus preventing the degradation of the membrane.

II. PROTEIN SYNTHESIS AND EXOCYTOSIS

Protein synthesis requires the code-bearing mRNA, amino acid–carrying tRNAs, and ribosomes (see Graphic 1-4). Proteins that will not be packaged are synthesized on **ribosomes** in the cytosol, whereas **noncytosolic proteins** (secretory, lysosomal, and membrane proteins) are synthesized on ribosomes that are translocated to the **surface of the RER**. The complex of mRNA and ribosomes is referred to as a **polysome**.

The **signal hypothesis** states that mRNAs that code for noncytosolic proteins possess a constant initial segment, the **signal codon**, which codes for a **signal protein**. As the mRNA enters the cytoplasm, it becomes associated with the small subunit of a ribosome. The small subunit has a binding site for the large subunit, the mRNA, as well as three binding sites (A, P, and E) for tRNAs.

Once the initiation process is completed, the **start codon** (AUG for the amino acid methionine) is recognized, and the **initiator tRNA** (bearing methionine) is attached to the **P site** (**peptidyl-tRNA–binding site**), the large subunit of the ribosome, which has corresponding binding sites for the small subunit attaches to it, and protein synthesis may begin. The next codon is recognized by the proper acylated tRNA, which then binds to the **A site** (**aminoacyl-tRNA–binding site**). Methionine is uncoupled from the initiator tRNA (at the P site), and a **peptide bond** is formed between the two amino acids (forming a **dipeptide**), so that the tRNA at the P site loses its amino acid and the tRNA at the A site now has two amino acids attached to it. The formation of this peptide bond is catalyzed by the enzyme **peptidyl transferase**, a part of the large ribosomal subunit. As the peptide bond is formed, the large subunit shifts

in relation to the small subunit, and the attached tRNAs wobble just enough to cause them to move just a little bit, so that the initiator tRNA (that lost its amino acid at the P site) moves to the **E site** (**Exit site**) and the tRNA that has two amino acids attached to it moves from the A site to the P site, freeing the A site. As this shifting occurs, the small ribosomal subunit moves the space of a single codon along the mRNA, so that the two ribosomal subunits are once again aligned with each other and the A site is located above the next codon on the mRNA strand. As a new tRNA with its associated amino acid occupies the A site (assuming that its anticodon matches the newly exposed codon of the mRNA), the initiator tRNA drops off the E site, leaving the ribosome. The dipeptide is uncoupled from the tRNA at the P site, and a peptide bond is formed between the dipeptide and the new amino acid, forming a tripeptide (as before, the reaction is catalyzed by the enzyme peptidyl transferase). The empty tRNA again moves to the E site to fall off the ribosome, as the tRNA bearing the tripeptide moves from the A site to the P site. In this fashion, the peptide chain is elongated to form a protein, and in the case of proteins that are to be packaged, form the **signal protein**.

The cytosol contains ribonucleated proteins known as **signal recognition particles** (**SRP**). An SRP binds to each signal protein, *inhibits the continuation of protein synthesis*, and the entire polysome proceeds to the RER. A **signal recognition particle receptor**, a transmembrane protein located in the membrane of the RER, recognizes and binds to the signal protein and at the same time properly positions the polysome on the cytoplasmic surface of the RER. The docking of the polysome results in the placement of the SRP-ribosome complex on a **protein translocator**, whose components congregate to form a pore in the RER membrane. The large subunit of the ribosome binds to and forms a tight seal with the protein translocator, aligning the pore in the ribosome with the pore in the protein translocator. The signal recognition particle leaves the polysome, permitting protein synthesis to resume, and the forming protein chain can enter the RER cisterna through the aqueous channel that penetrates the protein translocator. During this process, the enzyme **signal peptidase**, located in the RER cisterna, cleaves signal protein from the growing polypeptide chain. One of three **stop codons** (UGA, UAG, or UAA) indicates that the synthesis of the intended protein is completed and the A site becomes occupied by two **release factors**, eRF1 and eRF3, where the former has an affinity to all three stop codons. As before, the tRNA leaves the P site and occupies the E site where eRF3 in conjunction with eRF1 dislodges the protein chain from the tRNA and the remaining portion of the nascent protein enters the RER cisterna. The small and large subunits of the ribosome detach from each

other, fall off the RER and, along with the mRNA, return individually into the cytosol.

The newly synthesized protein is modified in the RER by glycosylation as well as by the formation of disulfide bonds, following which the linear protein is folded into its proper globular form. The newly formed protein is transported in COPII-coated **transfer vesicles** to the vesicular-tubular cluster and from there in COPI-coated vesicles to the *cis*-Golgi network and from there to the *cis* face for further processing.

Within the *cis* face, the mannose groups of lysosomal enzymes are phosphorylated. Nonphosphorylated mannose groups are removed, and galactose and sialic acid residues are added (**terminal glycosylation**) in the ***cis*** and **medial** cisternae of the Golgi apparatus. Also within the medial cisternae, *N*-acetylglucosamine may be added to the protein. Final modification occurs in the *trans* cisterna, where selected amino acid residues are phosphorylated and sulfated, and galactose and sialic acid may be added to the protein. Modified proteins are then transported from the Golgi apparatus to the TGN for packaging and sorting.

All transfers between the various faces of the Golgi apparatus including the TGN probably occur via COPI-coated vesicles. (A concurrent theory suggests the possibility of cisternal maturation, e.g., as the vesicular-tubular cluster matures, it is transformed into the various faces of the Golgi and it is replaced by the coalescence of newly derived transfer vesicles.) Mannose-6-phosphate receptors in the TGN recognize and package enzymes destined for lysosomes. These **lysosomal enzymes** leave the TGN in clathrin-coated vesicles. **Regulated secretory proteins** are separated and are also packaged in clathrin-coated vesicles. **Membrane proteins** and proteins destined for constitutive (unregulated) transport are packaged in non–clathrin-coated vesicles.

CLINICAL CONSIDERATIONS

Lysosomal Storage Diseases

Certain individuals suffer from **lysosomal storage diseases**, which involve a hereditary deficiency in the ability of their lysosomes to degrade the contents of their endolysosomes. One of the best-characterized examples of these diseases is **Tay-Sachs disease** that occurs mostly in children whose parents are descendants of Northeast European Jews. Since the lysosomes of these children are unable to catabolize GM2 gangliosides, due to hexosaminidase deficiency,

their neurons accumulate massive amounts of this ganglioside in endolysosomes of ever-increasing diameters. As the endolysosomes increase in size, they obstruct neuronal function and the child dies by the 3rd year of life.

Zellweger's Disease

Zellweger's disease is an inherited autosomal recessive disorder that interferes with normal peroxisomal biogenesis whose characteristics include renal cysts, hepatomegaly, jaundice, hypotonia of the muscular system, and cerebral demyelination resulting in psychomotor retardation.

Cancer

Recent studies have suggested that most **cancers** arise not from mutations in individual genes but from the formation of aneuploidy. In fact, within the same tumor, the chromosomal configurations of individual cells vary greatly, and the DNA content of the cells may be 50% to 200% of the normal somatic cell. It is interesting to note that in the apparently chaotic reshuffling and recombination of chromosomes in cancer cells, there appears to be an order, as in Burkitt's lymphoma, where chromosomes 3, 13, and 17 usually displayed translocations and chromosomes 7 and 20 were usually missing segments.

Hereditary Hemochromatosis

Excessive iron storage in **hereditary hemochromatosis**, untreated, can be a lethal disorder. The individual absorbs too much iron, which accumulates in the parenchymal cells of vital organs such as the liver, pancreas, and heart. Because it may affect organs in different sequence, the symptoms vary and diagnosis may be difficult. Testing the blood levels for high concentration of ferritin and transferrin can provide definitive diagnosis, which can be confirmed by genetic testing. Since this is a hereditary disorder, the close relatives of the positive individual should also undergo genetic testing.

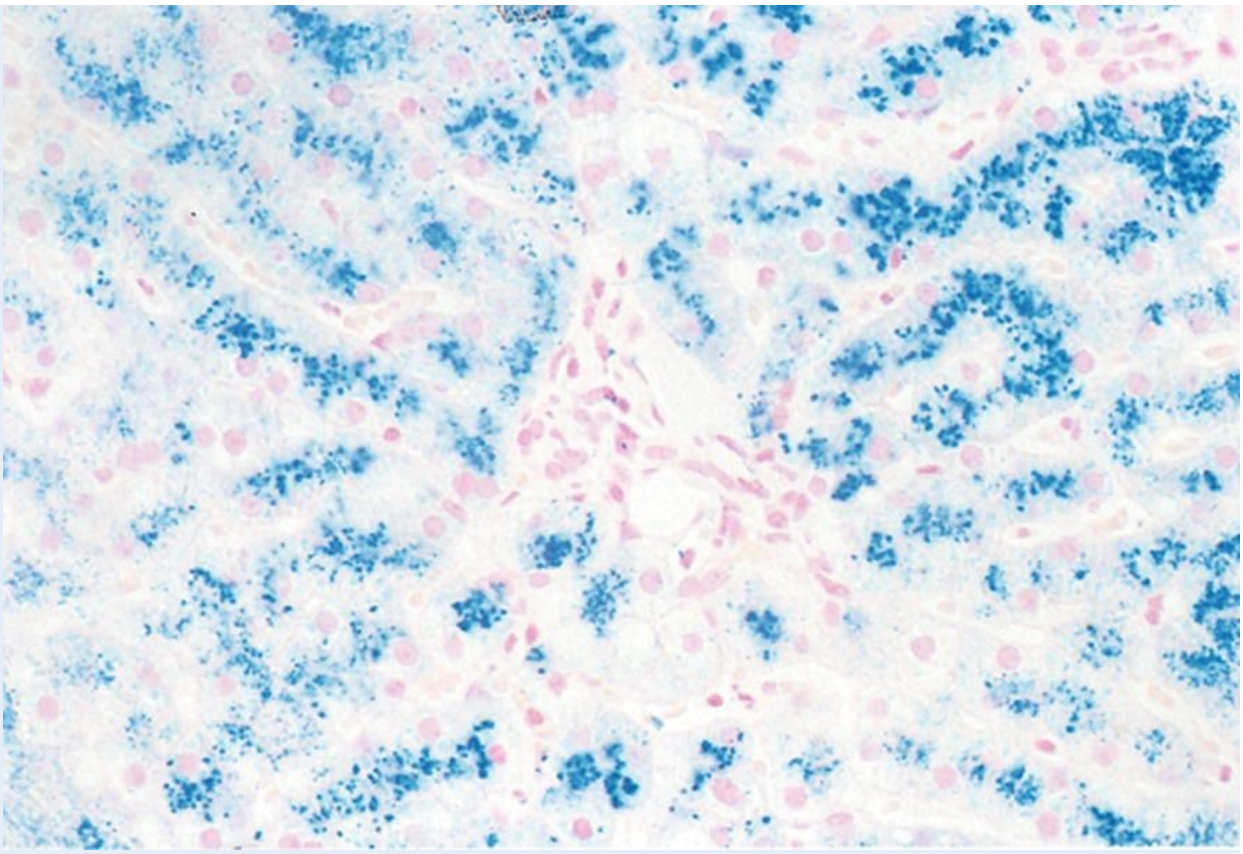

In the case of the liver, displayed in this photomicrograph of a Prussian blue–stained specimen, the lysosomes of hepatocytes are congested by large accumulations of iron (appearing as small, granular deposits). (Reprinted from Rubin E, Strayer DS, et al., eds. Rubin's Pathology. Clinicopathologic Foundations of Medicine, 7th ed. Baltimore: Lippincott Williams & Wilkins, 2014. p. 11, with permission.)

Hydropic Swelling

When cells become injured by coming into contact with toxins, are placed in areas of low or high temperature or low oxygen concentration, as well as being exposed to various inimical conditions, their cytoplasm swells and takes on a pale appearance. This characteristic is usually reversible and is called **hydropic swelling**. Usually, the nuclei occupy their normal position, and their organelle content remains unaltered, but the organelles are located farther away from each other and, viewed with the electron microscope, it is noted that the cisternae of their endoplasmic reticulum is dilated.

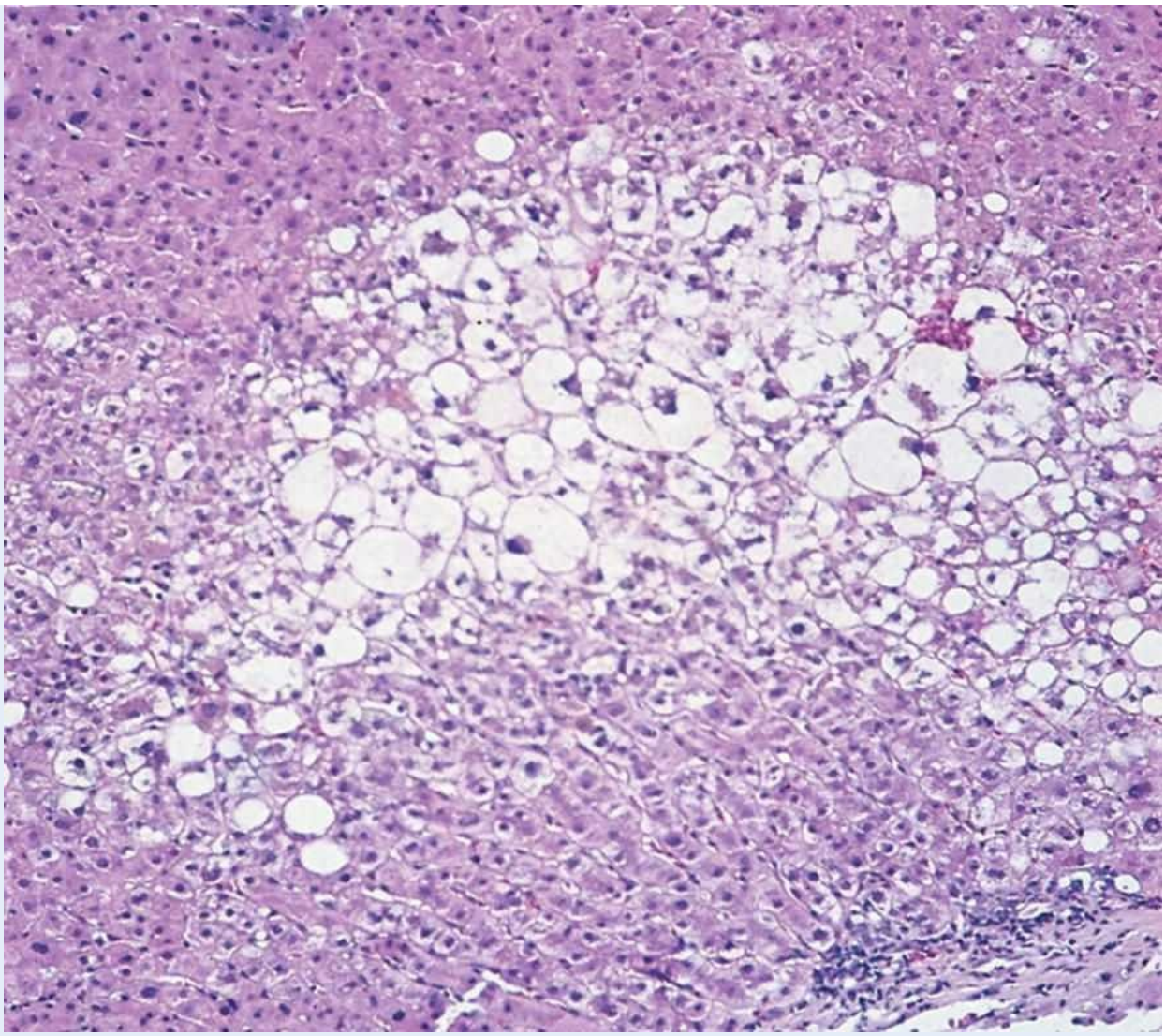

This light photomicrograph of a liver of a patient with toxic hepatic injury shows hydropic swelling. Note that the affected cells are enlarged with accumulations of fluid, but the nuclei of most cells appear to be at their normal location. The cells at the periphery seem to be healthy. (Reprinted from Rubin E, Strayer DS, et al., eds. Rubin's Pathology. Clinicopathologic Foundations of Medicine, 7th ed. Baltimore: Lippincott Williams & Wilkins, 2014. p. 4, with permission.)

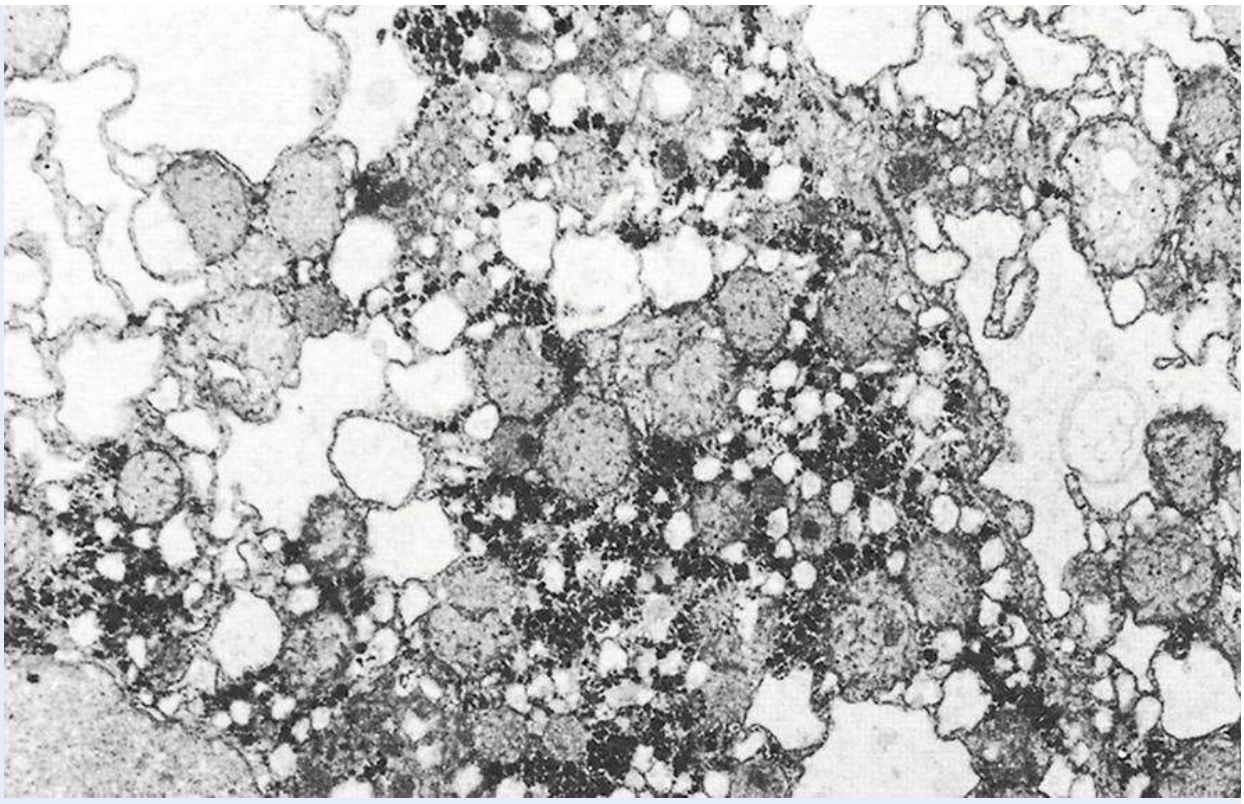

An electron micrograph of a liver with hydropic swelling shows enlarged cisternae of the endoplasmic reticulum that causes the liver cells to be swollen. (Reprinted from Rubin E, Strayer DS, et al., eds. Rubin's Pathology. Clinicopathologic Foundations of Medicine, 7th ed. Baltimore: Lippincott Williams & Wilkins, 2014. p. 4, with permission.)

Genital Herpes Infection

One of the most common sexually transmitted diseases is **herpes simplex virus** infection of the cervix (although **HSV-1**, usually associated with cold sores on the lips and, occasionally, the eyes, can also be a causative factor). Usually, infection by herpes simplex virus displays the presence of painful blisters that discharge a clear fluid, form a scab within a week or so, and disappear. During this episode, the genital area in females is painful, and urination may be accompanied by a burning feeling. However, if the affected region is the cervix or the vagina, the pain may be much less severe. When the blisters break, the fluid within them is filled with HSV, and the individual is infectious. Subsequent to the outbreak of the blistering, the virus retreats, along nerve fibers, into the ganglion and remains there until the next episode. HSV infections cannot be cured, but the severity of the pain and the duration of the episode can be lessened by antiviral agents.

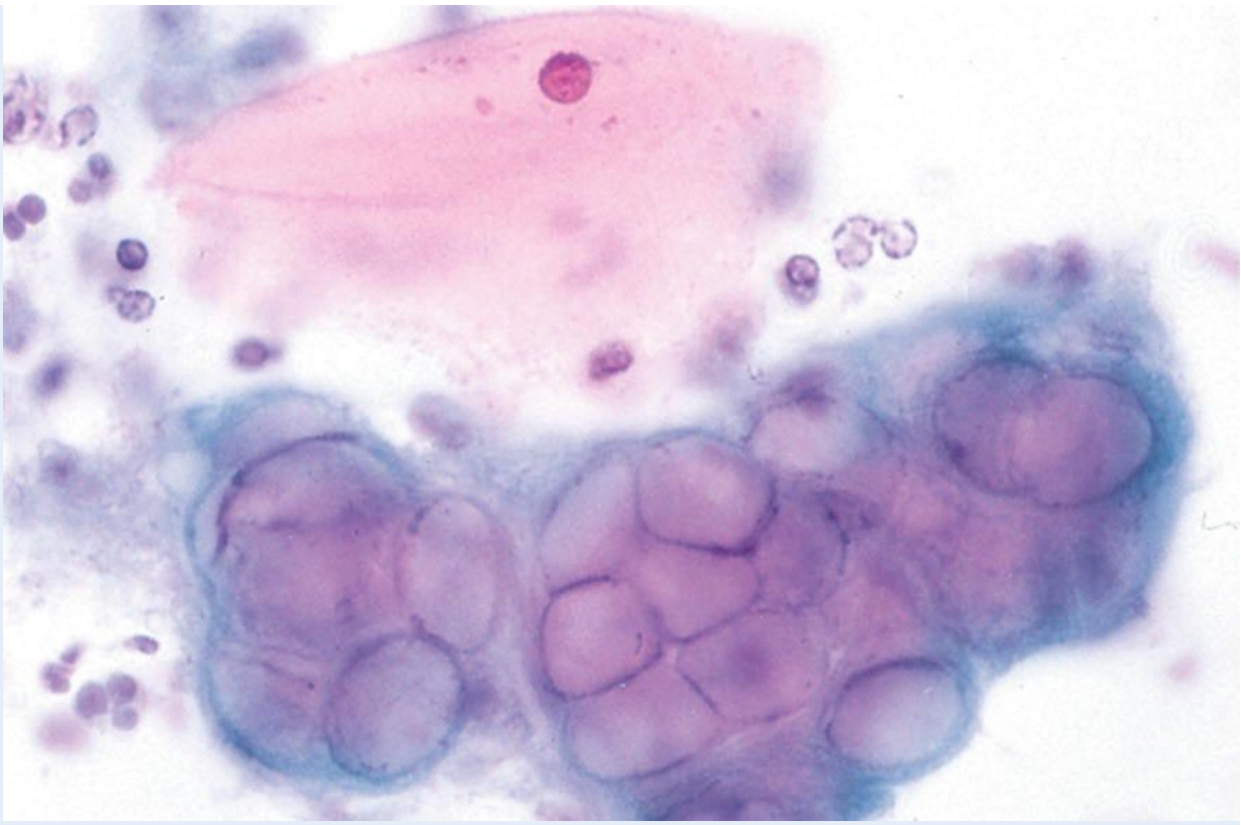

Note the healthy epithelial cell with its pink cytoplasm with its healthy-appearing nucleus. The infected epithelial cells possess multiple nuclei with “ground-glass” appearance and with peripherally located chromatin. (Reprinted from Rubin E, Strayer DS, et al., eds. Rubin's Pathology. Clinicopathologic Foundations of Medicine, 5th ed. Baltimore: Lippincott Williams & Wilkins, 2008. p. 1268, with permission.)

GRAPHIC 1-1 The Cell

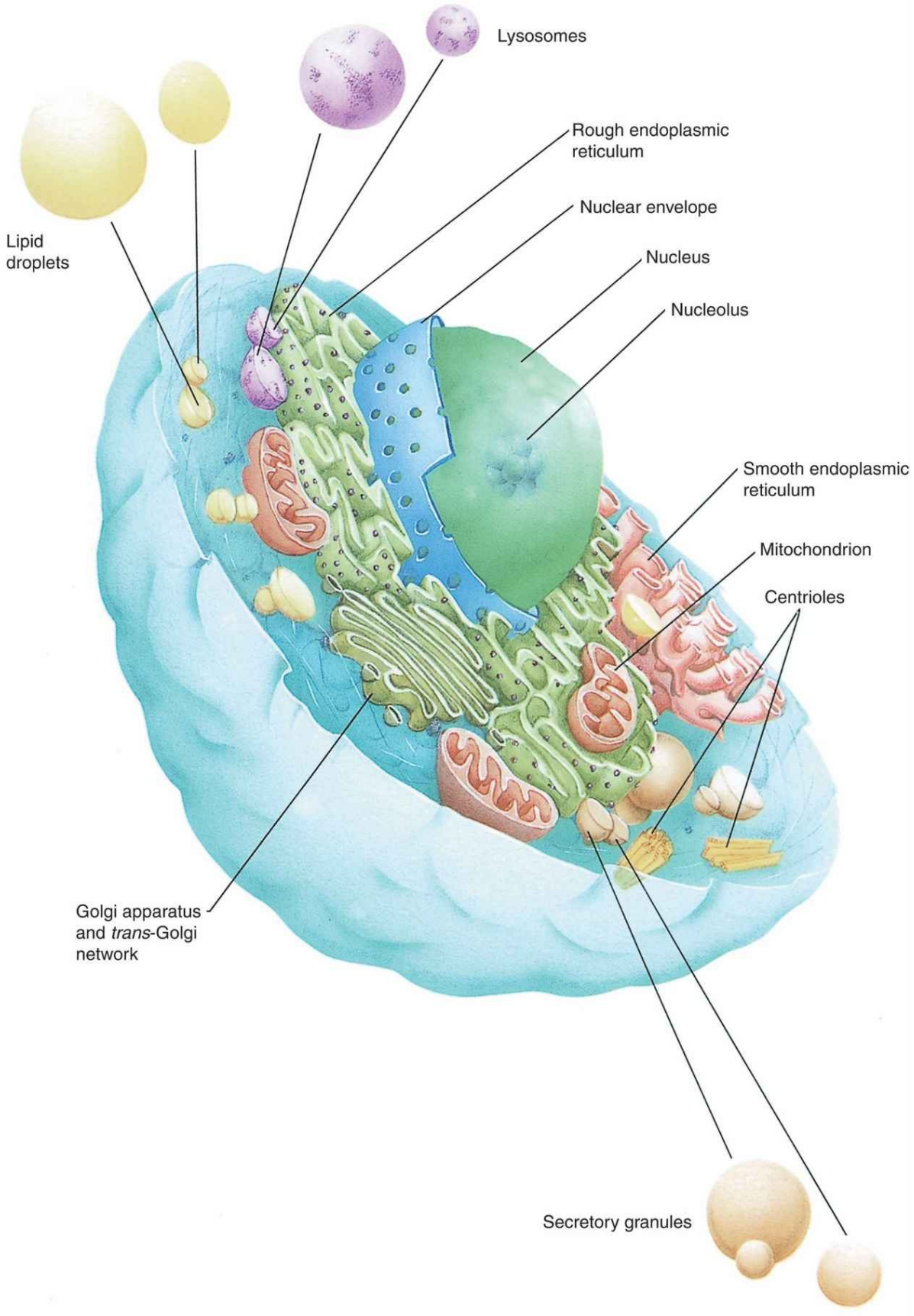
Lysosomes
Rough endoplasmic reticulum
Nuclear envelope
Lipid droplets
Nucleus
Nucleolus
Smooth endoplasmic reticulum
Mitochondrion
Centrioles
Golgi apparatus and *trans*-Golgi network
Secretory granules

GRAPHIC 1-2 The Organelles

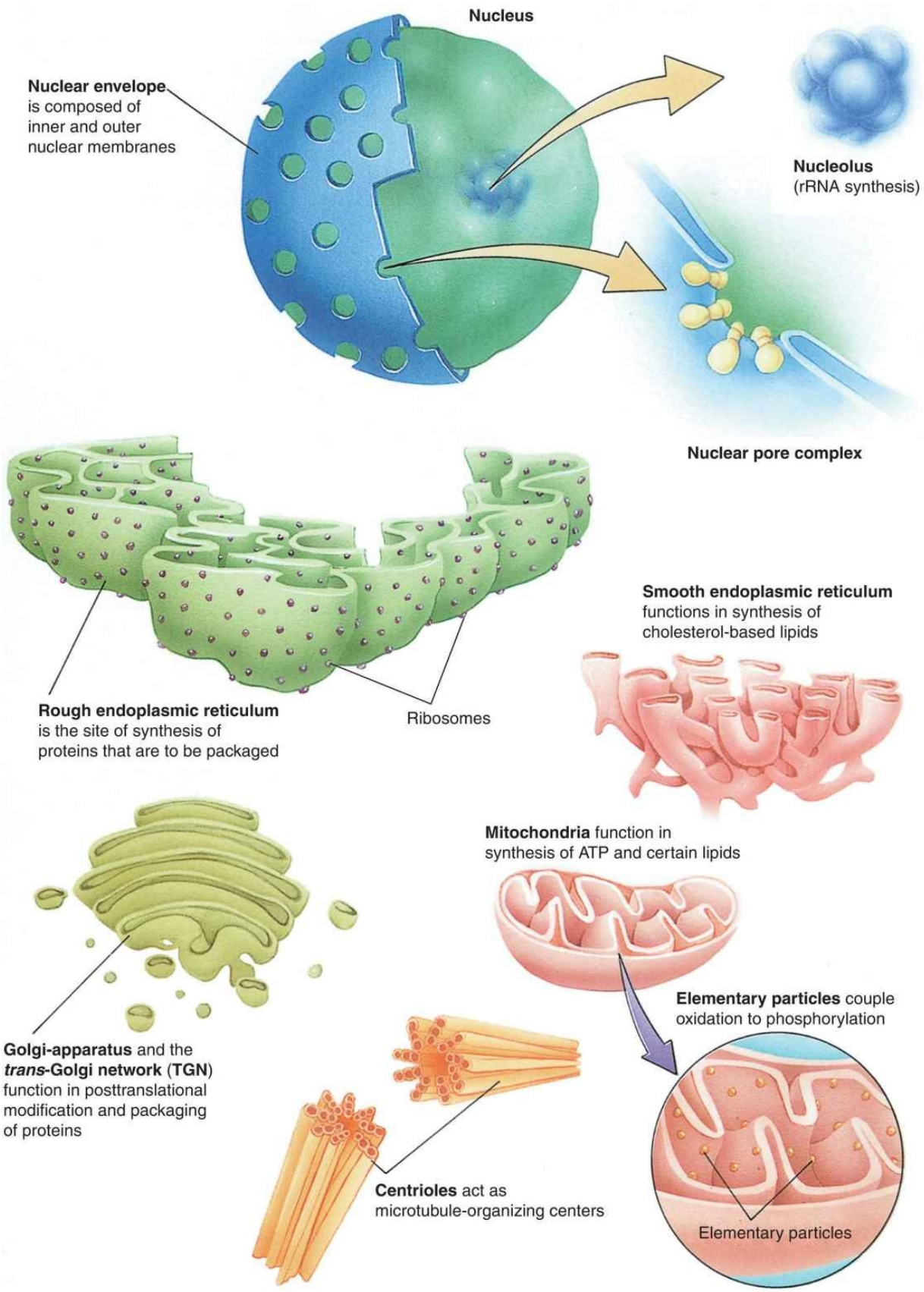
Nucleus
Nuclear envelope is composed of inner and outer nuclear membranes
Nucleolus (rRNA synthesis)
Nuclear pore complex
Smooth endoplasmic reticulum functions in synthesis of cholesterol-based lipids
Rough endoplasmic reticulum is the site of synthesis of proteins that are to be packaged
Ribosomes
Mitochondria function in synthesis of ATP and certain lipids
Elementary particles couple oxidation to phosphorylation
Golgi-apparatus and the trans-Golgi network (TGN) function in posttranslational modification and packaging of proteins
Centrioles act as microtubule-organizing centers
Elementary particles

GRAPHIC 1-3 Membranes and Membrane Trafficking

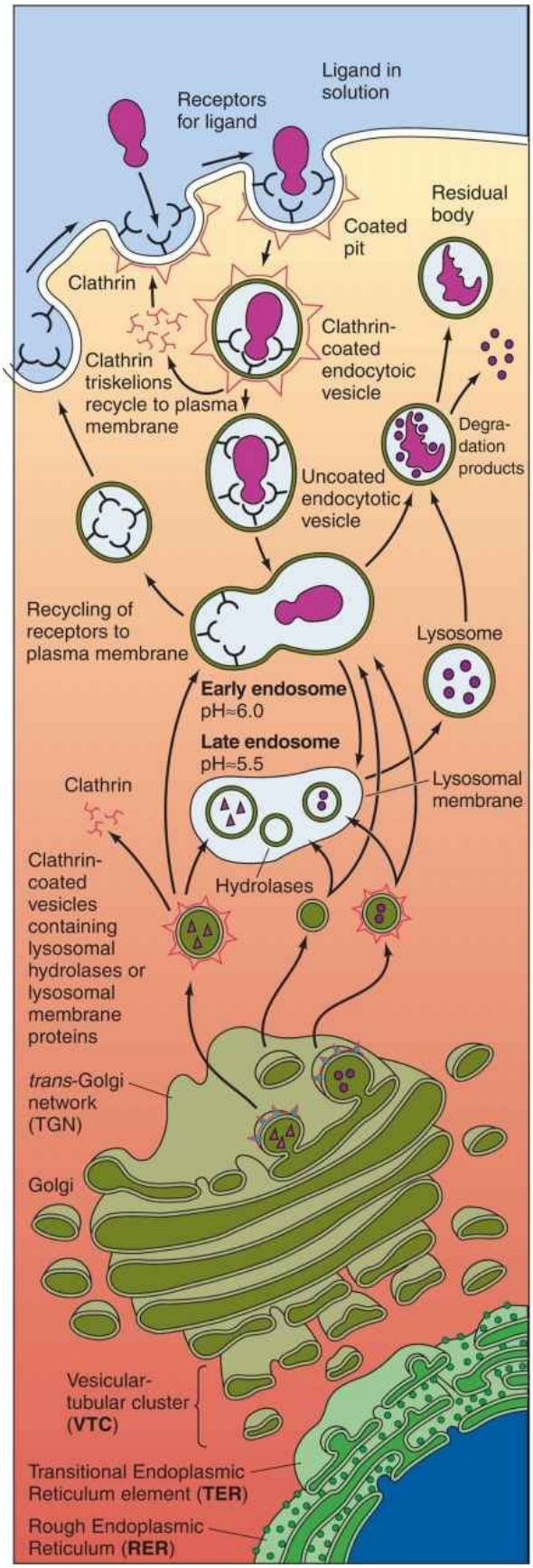

Signaling molecules bind to **receptors** (integral proteins) embedded in the cell membrane and initiate a specific sequence of responses. Receptors permit the endocytosis of a much greater concentration of ligands than would be otherwise possible. This process, **receptor-mediated endocytosis**, involves the formation of **clathrin-coated endocytic vesicles**. Once within the cell, the vesicle sheds its clathrin coat and fuses with an early endosome (pH ≅ 6) where the receptor is uncoupled from the ligand. The receptors are carried from the early endosome into a system of tubular vesicles, known as the **recycling endosome**, from which the receptors are returned to the cell membrane.

The ligand is transferred by the use of multivesicular bodies from the early endosome to another system of vesicles, late endosomes, located deeper in the cytoplasm. **Late endosomes** are more acidic (pH ≅ 5.5) and it is here that the ligand begins to be degraded. Late endosomes receive lysosomal hydrolases and lysosomal membranes, and in that fashion late endosomes probably are transformed into lysosomes (pH ≅ 5.0). Hydrolytic enzymes of the lysosomes degrade the ligand, releasing the usable substances for utilization by the cell, whereas the indigestible remnants of the ligand may remain in vesicles, **residual bodies**, within the cytoplasm.

GRAPHIC 1-4 Protein Synthesis and Exocytosis

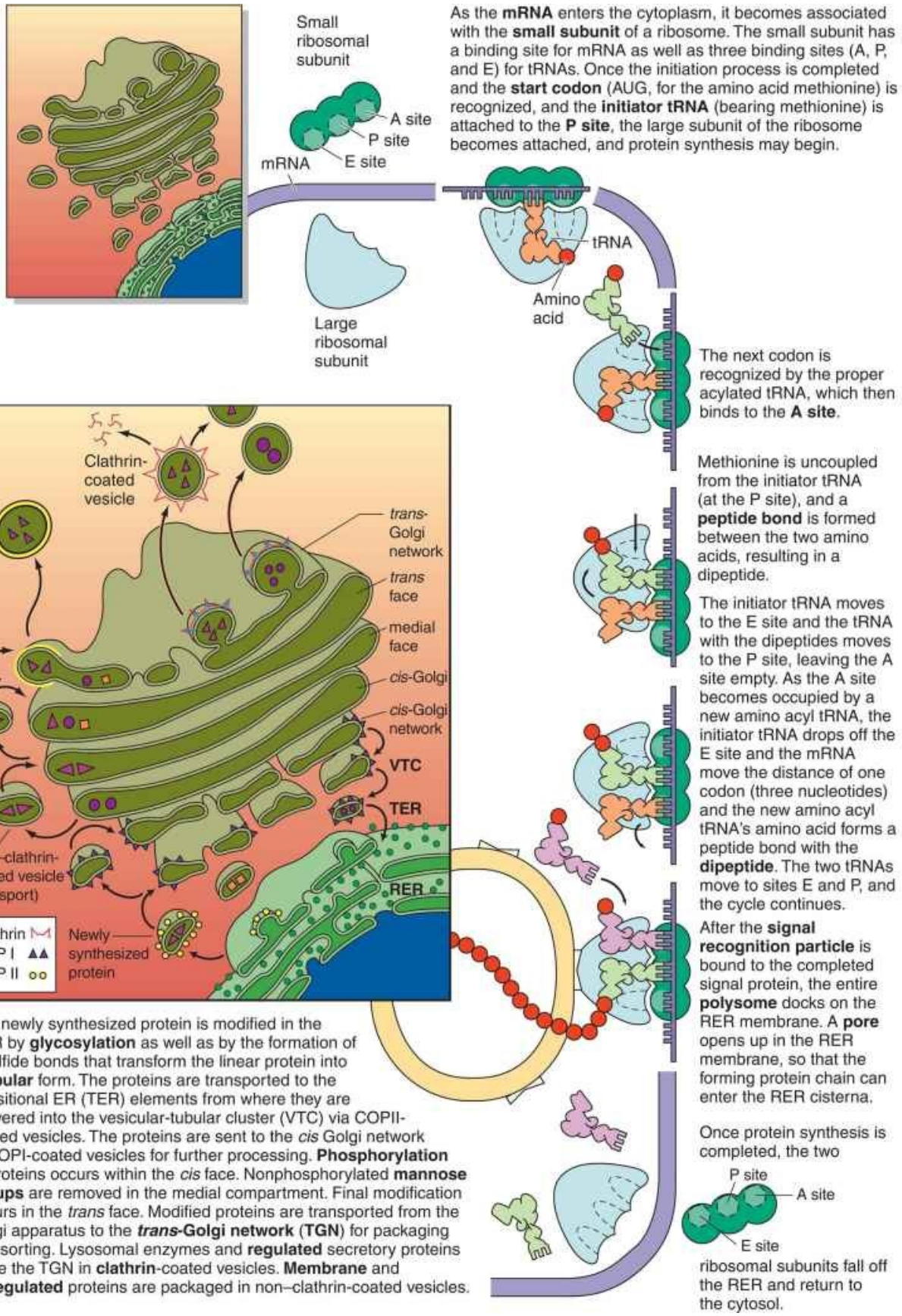

As the **mRNA** enters the cytoplasm, it becomes associated with the **small subunit** of a ribosome. The small subunit has a binding site for mRNA as well as three binding sites (A, P, and E) for tRNAs. Once the initiation process is completed and the **start codon** (AUG, for the amino acid methionine) is recognized, and the **initiator tRNA** (bearing methionine) is attached to the **P site**, the large subunit of the ribosome becomes attached, and protein synthesis may begin.

The next codon is recognized by the proper acylated tRNA, which then binds to the **A site**.

Methionine is uncoupled from the initiator tRNA (at the P site), and a **peptide bond** is formed between the two amino acids, resulting in a dipeptide.

The initiator tRNA moves to the E site and the tRNA with the dipeptides moves to the P site, leaving the A site empty. As the A site becomes occupied by a new amino acyl tRNA, the initiator tRNA drops off the E site and the mRNA move the distance of one codon (three nucleotides) and the new amino acyl tRNA's amino acid forms a peptide bond with the **dipeptide**. The two tRNAs move to sites E and P, and the cycle continues.

After the **signal recognition particle** is bound to the completed signal protein, the entire **polysome** docks on the RER membrane. A **pore** opens up in the RER membrane, so that the forming protein chain can enter the RER cisterna.

Once protein synthesis is completed, the two

P site
A site
E site

ribosomal subunits fall off the RER and return to the cytosol.

The newly synthesized protein is modified in the RER by **glycosylation** as well as by the formation of disulfide bonds that transform the linear protein into **globular** form. The proteins are transported to the transitional ER (TER) elements from where they are delivered into the vesicular-tubular cluster (VTC) via COPII-coated vesicles. The proteins are sent to the *cis* Golgi network in COPI-coated vesicles for further processing. **Phosphorylation** of proteins occurs within the *cis* face. Nonphosphorylated **mannose groups** are removed in the medial compartment. Final modification occurs in the *trans* face. Modified proteins are transported from the Golgi apparatus to the ***trans*-Golgi network** (**TGN**) for packaging and sorting. Lysosomal enzymes and **regulated** secretory proteins leave the TGN in **clathrin**-coated vesicles. **Membrane** and **unregulated** proteins are packaged in non–clathrin-coated vesicles.

PLATE 1-1 Typical Cell

FIGURE 1 Cells. Monkey. Plastic section. ×1,323.

The typical cell is a membrane-bound structure that consists of a **nucleus** (N) and **cytoplasm** (C). Although the cell membrane is too thin to be visualized with the light microscope, the outline of the cell approximates the cell membrane (*arrowheads*). Observe that the outline of these particular cells more or less approximates a rectangle in shape. Viewed in three dimensions, these cells are said to be tall cuboidal in shape, with a centrally placed nucleus. The **nucleolus** (n) is clearly evident, as are the chromatin granules (*arrows*) that are dispersed around the periphery as well as throughout the nucleoplasm.

FIGURE 2 Cells. Monkey. Plastic section. ×540.

Cells may possess tall, thin morphologies, like those of a collecting duct of the kidney. Their **nuclei** (N) are located basally, and their lateral cell membranes (*arrowheads*) are outlined. Because these cells are epithelially derived, they are separated from **connective tissue elements** (CT) by a **basal membrane** (BM).

FIGURE 3 Cells. Monkey. Plastic section. ×540.

Cells come in a variety of sizes and shapes. Note that the **epithelium** (E) that lines the **lumen** of the bladder is composed of numerous layers. The surface-most layer consists of large, dome-shaped cells, some occasionally displaying two **nuclei** (N). The granules evident in the cytoplasm (*arrowhead*) are glycogen deposits. Cells deeper in the epithelium are elongated and narrow, and their nuclei (*arrow*) are located in their widest region.

FIGURE 4 Cells. Monkey. Plastic section. ×540.

Some cells possess a rather unusual morphology, as exemplified by the **Purkinje cell** (PC) of the cerebellum. Note that the **nucleus** (N) of the cell is housed in its

widest portion, known as the soma (perikaryon). The cell possesses several cytoplasmic extensions, **dendrites** (De), and a single axon. This nerve cell integrates the numerous digits of information that it receives from other nerve cells that synapse on it.

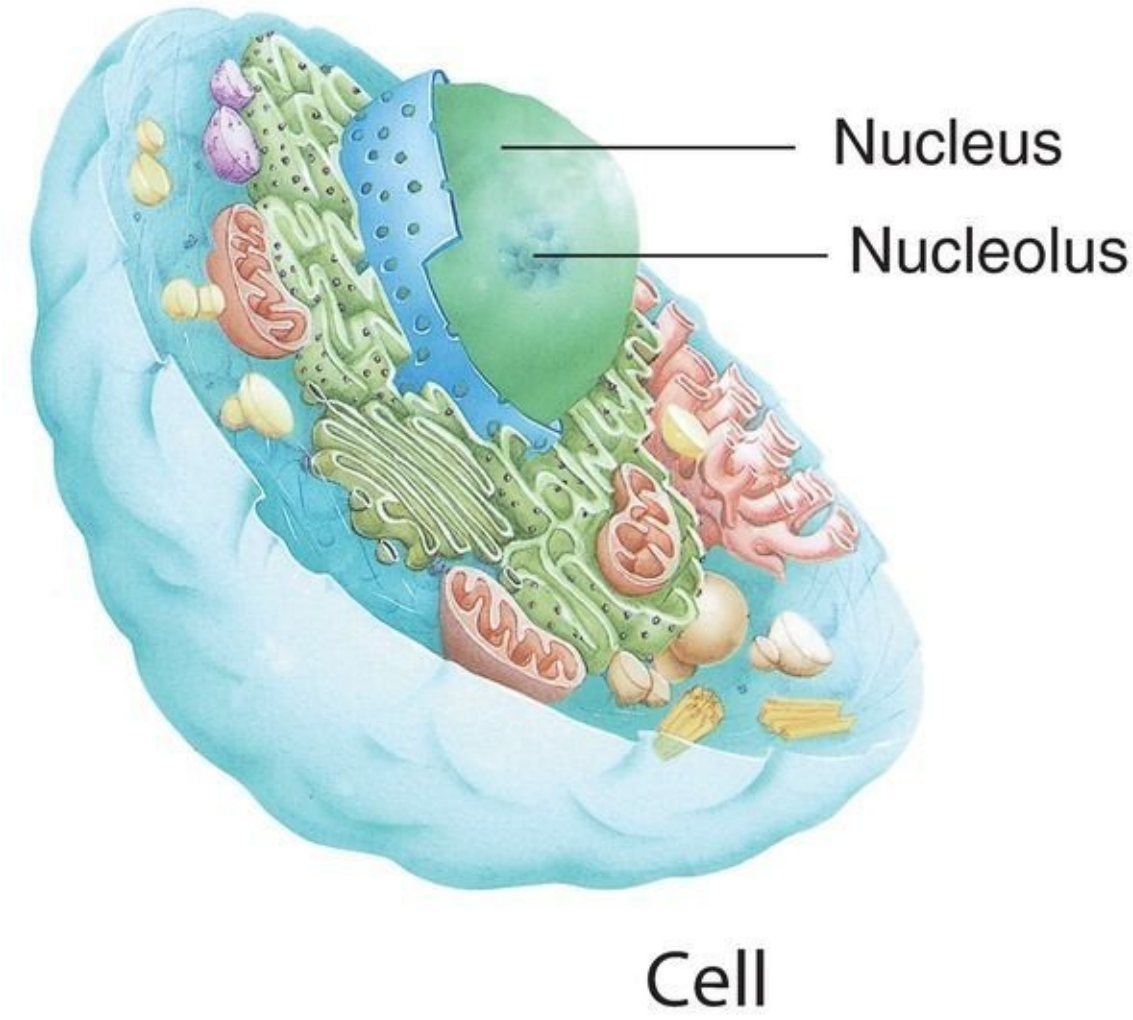

Cell

KEY					
BM	basal membrane	**De**	dendrite	**N**	nucleus
C	cytoplasm	**E**	epithelium	**n**	nucleolus
CT	connective tissue	**L**	lumen	**PC**	Purkinje cell

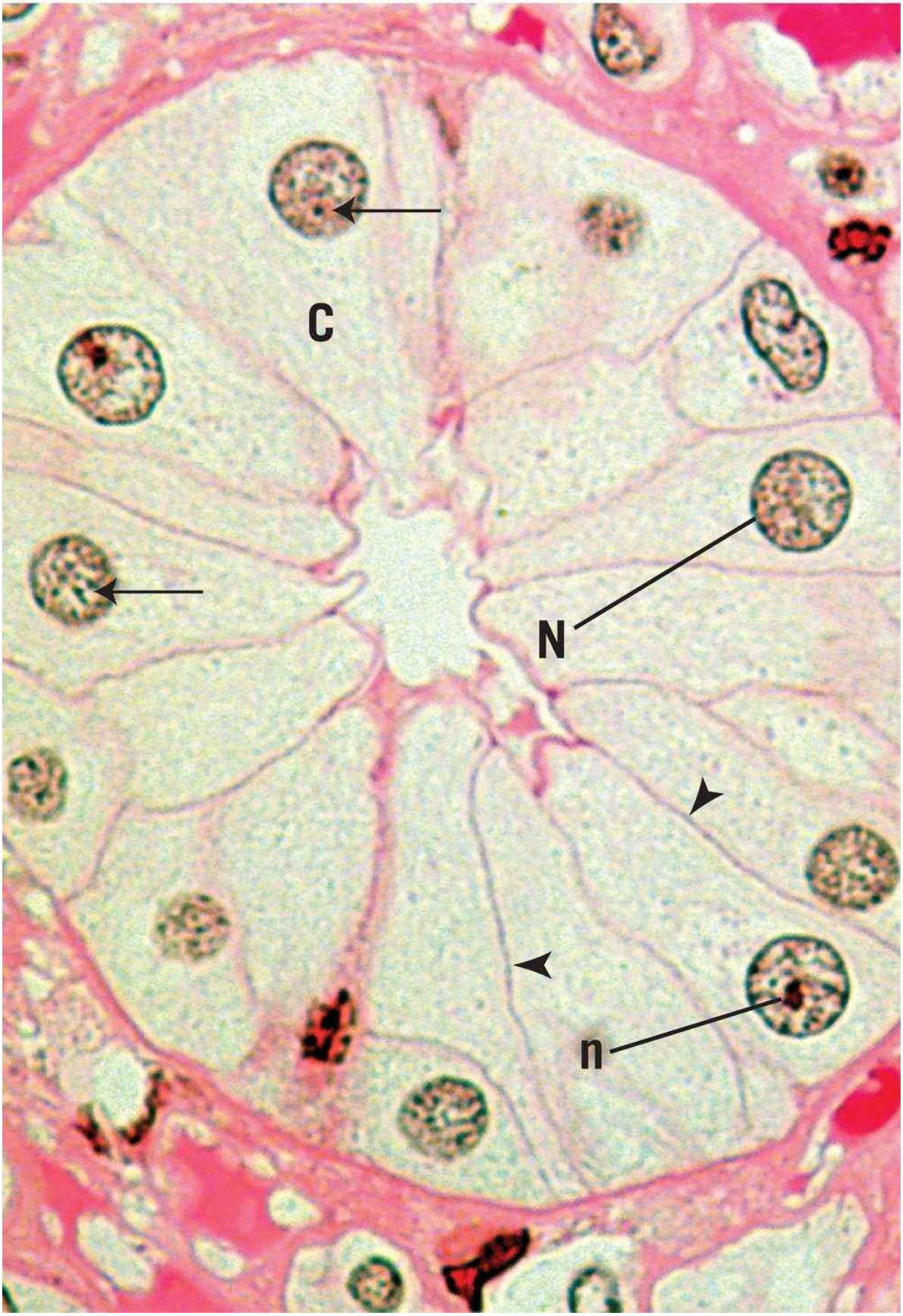
C
N
n

FIGURE 1

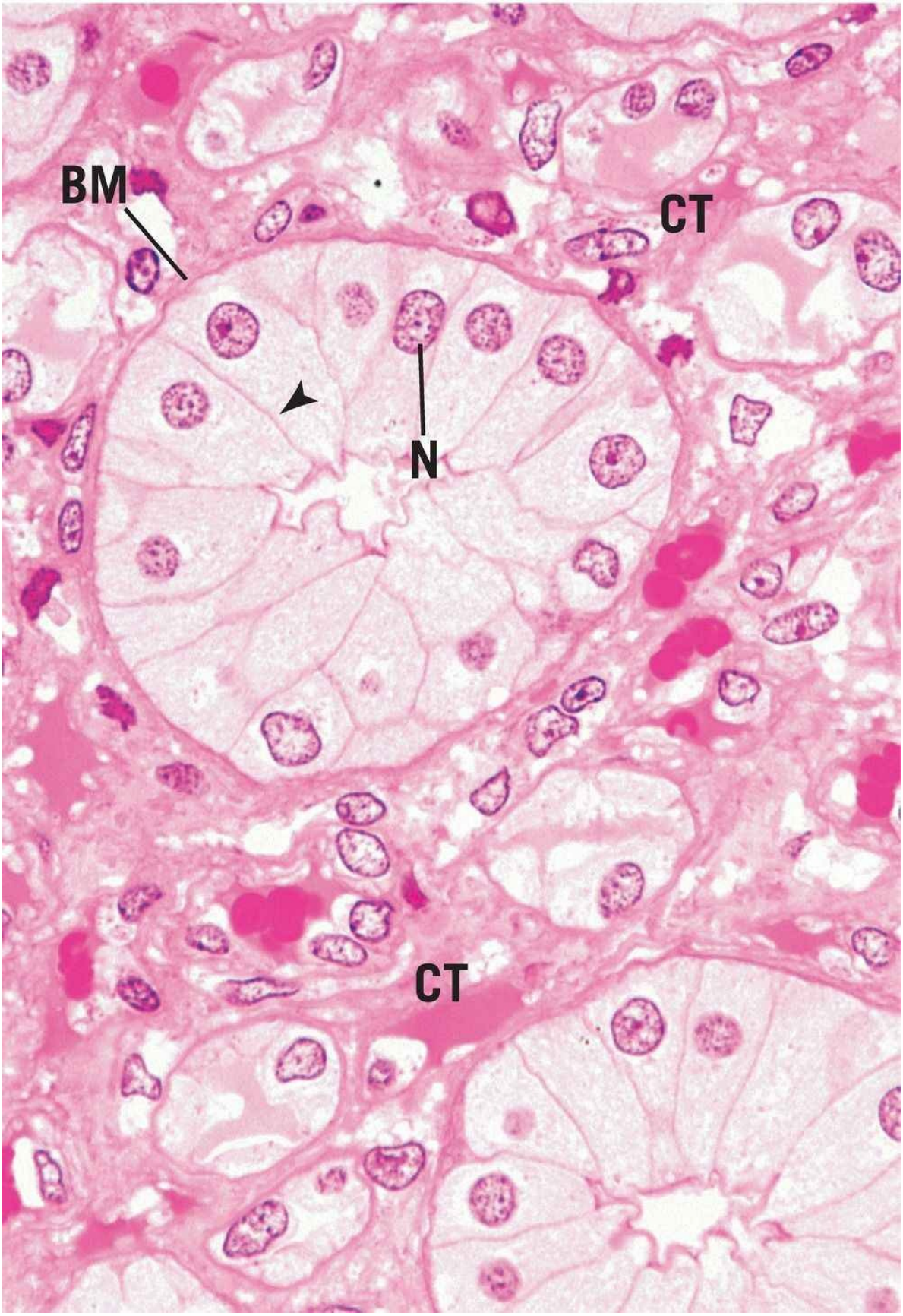
BM
CT
N
CT

FIGURE 2

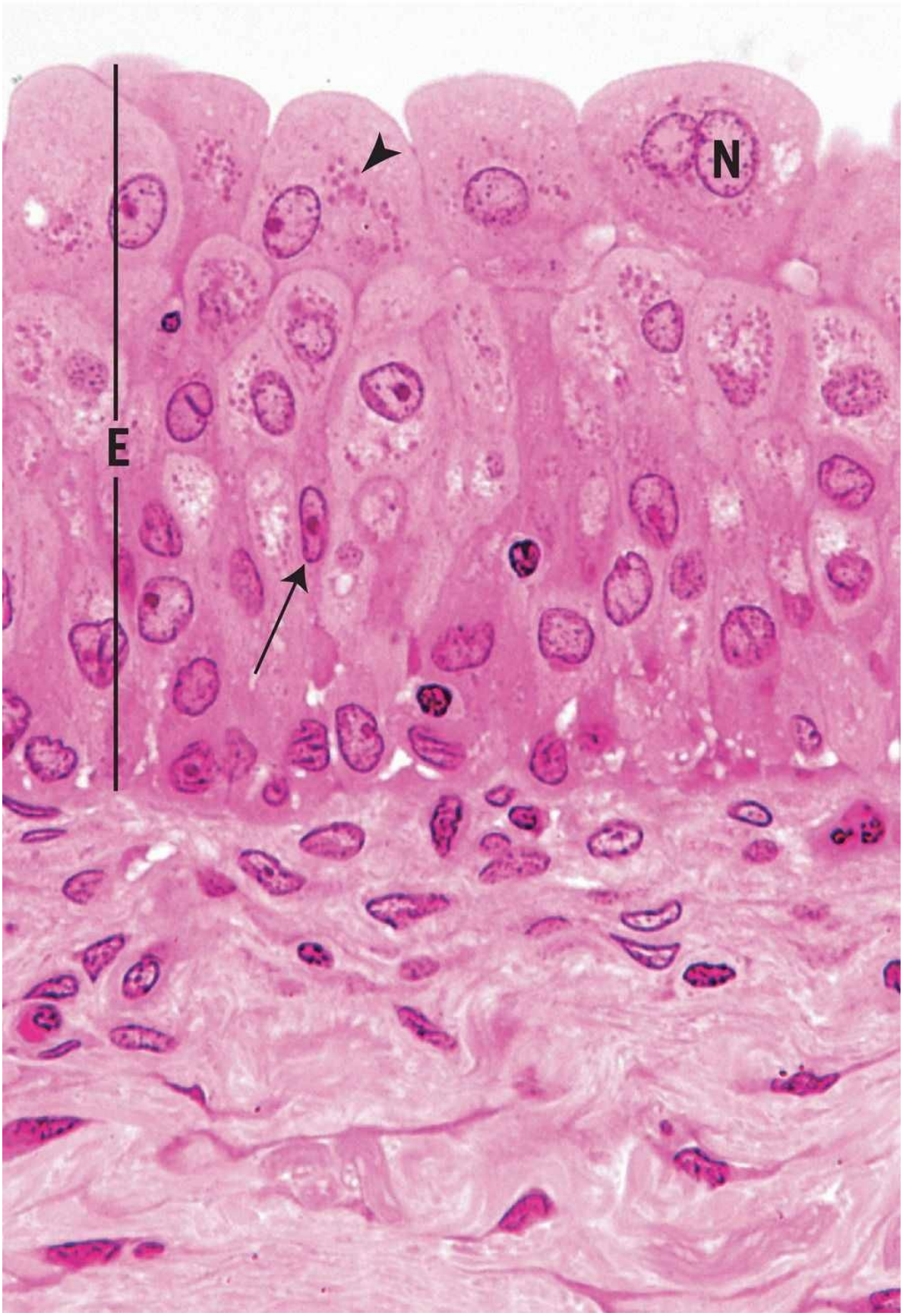
N
E

FIGURE 3

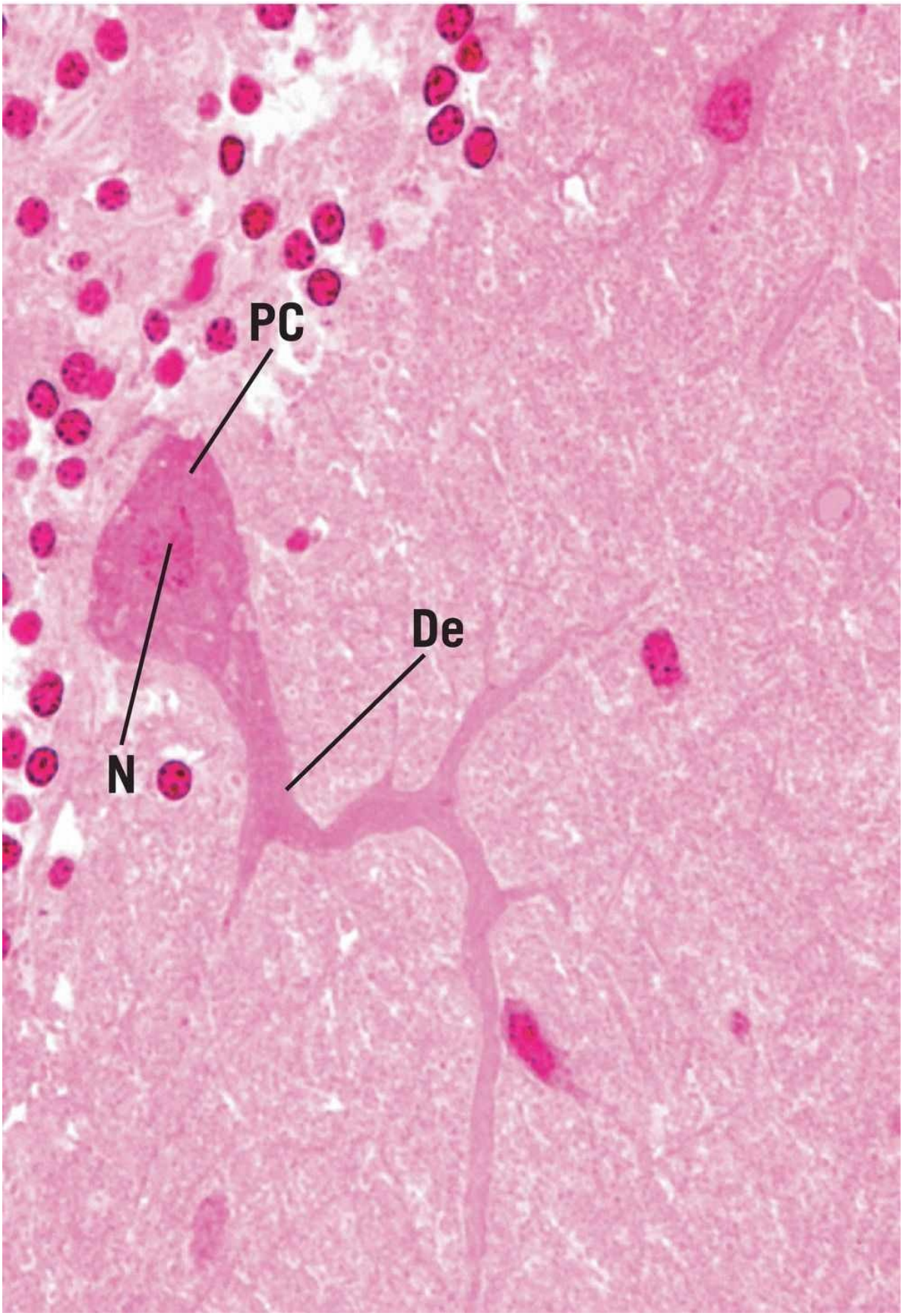
PC
De
N

FIGURE 4

PLATE 1-2 Cell Organelles and Inclusions

FIGURE 1 Gray matter of the spinal cord: Nucleus and Nissl bodies. Human. Paraffin section. ×540.

The motor neurons of the spinal cord are multipolar neurons because they possess numerous processes arising from an enlarged **soma** (S), which houses the **nucleus** (N) and various organelles. Observe that the nucleus displays a large, densely staining **nucleolus** (n). The cytoplasm also presents a series of densely staining structures known as **Nissl bodies** (NB), which have been demonstrated by electron microscopy to be rough endoplasmic reticulum. The staining intensity is due to the presence of ribonucleic acid of the ribosomes studding the surface of the rough endoplasmic reticulum.

FIGURE 2 Mucosa of the duodenum. Mast cell in the connective tissue. Monkey. Plastic section. ×540.

The **connective tissue** (CT) subjacent to the epithelial lining of the small intestines is richly endowed with **mast cells** (MC). The granules (*arrows*) of mast cells are distributed throughout their cytoplasm and are released along the entire periphery of the cell. These small granules contain histamine and heparin as well as additional pharmacologic agents. Note that the **epithelial cells** (EC) are tall and columnar in morphology and that **leukocytes** (Le) are migrating, via intercellular spaces, into the **lumen** (L) of the intestines. *Arrowheads* point to terminal bars, junctions between epithelial cells. The **brush border** (BB) has been demonstrated by electron microscopy to be microvilli.

FIGURE 3 Zymogen granules. Pancreas. Monkey. Plastic section. ×540.

The exocrine portion of the pancreas produces enzymes necessary for proper

digestion of ingested food materials. These enzymes are stored by the pancreatic cells as **zymogen granules** (ZG) until their release is effected by hormonal activity. Note that the parenchymal cells are arranged in clusters known as **acini** (Ac), with a central lumen into which the secretory product is released. Observe that the zymogen granules are stored in the apical region of the cell, away from the basally located **nucleus** (N). *Arrows* indicate the lateral cell membranes of adjacent cells of an acinus.

FIGURE 4 Mucous secretory products. Goblet cells. Large intestine. Monkey. Plastic section. ×540.

The glands of the large intestine house **goblet cells** (GC), which manufacture a large amount of mucous material that acts as a lubricant for the movement of the compacted residue of digestion. Each goblet cell possesses an expanded apical portion, the **theca** (T), which contains the secretory product of the cell. The base of the cell is compressed and houses the **nucleus** (N) as well as the organelles necessary for the synthesis of the mucinogen—namely, the rough endoplasmic reticulum and the Golgi apparatus. *Arrows* indicate the lateral cell membranes of contiguous goblet cells.

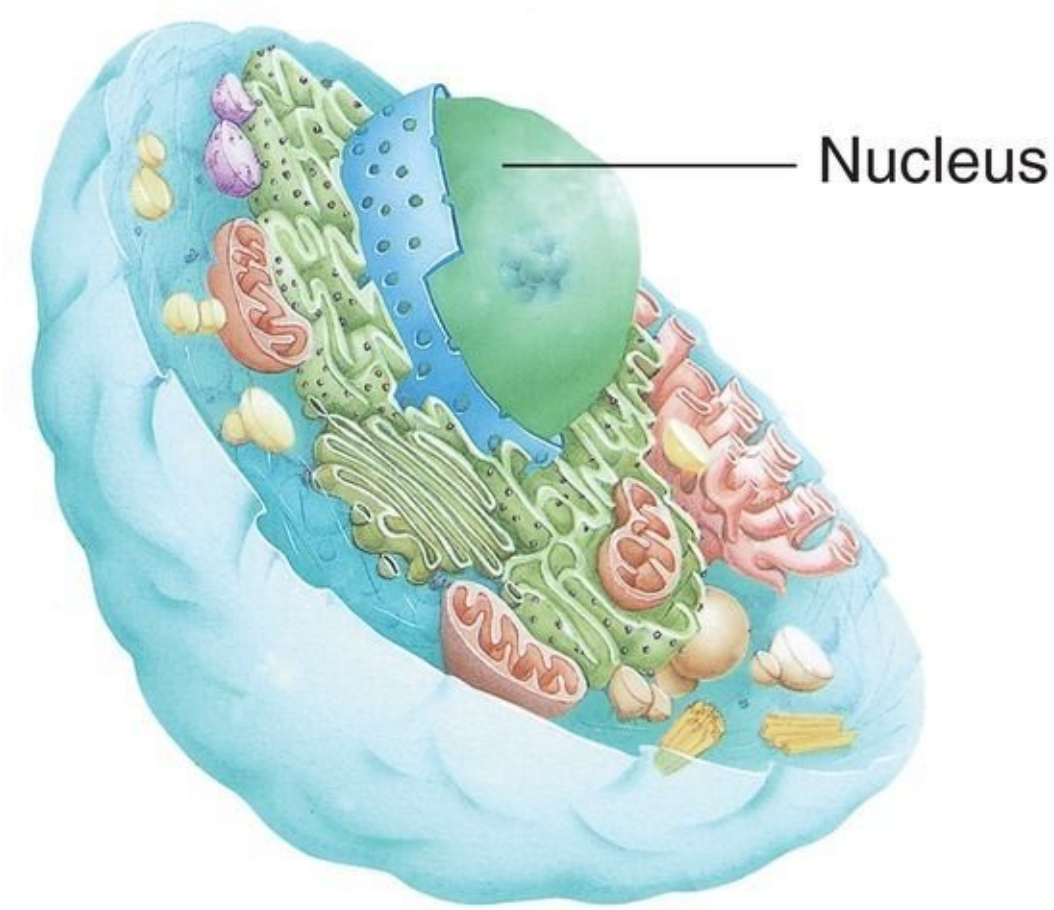

Cell

KEY					
Ac	acinus	**L**	lumen	**NB**	Nissl body
BB	brush border	**Le**	leukocyte	**S**	soma
CT	connective tissue	**MC**	mast cell	**T**	theca
EC	epithelial cell	**N**	nucleus	**ZG**	zymogen granule
GC	goblet cell	**n**	nucleolus		

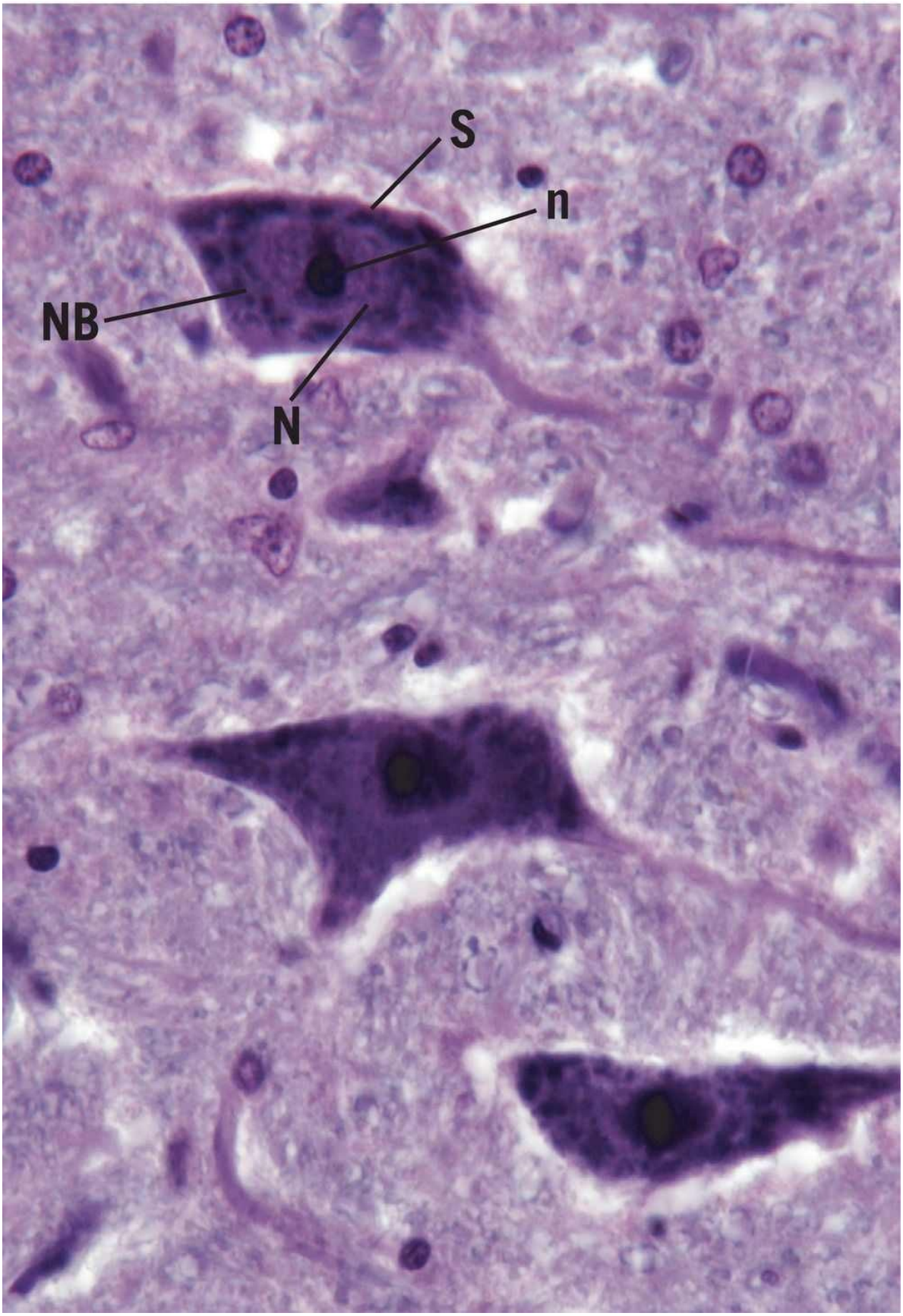
S
n
NB
N

FIGURE 1

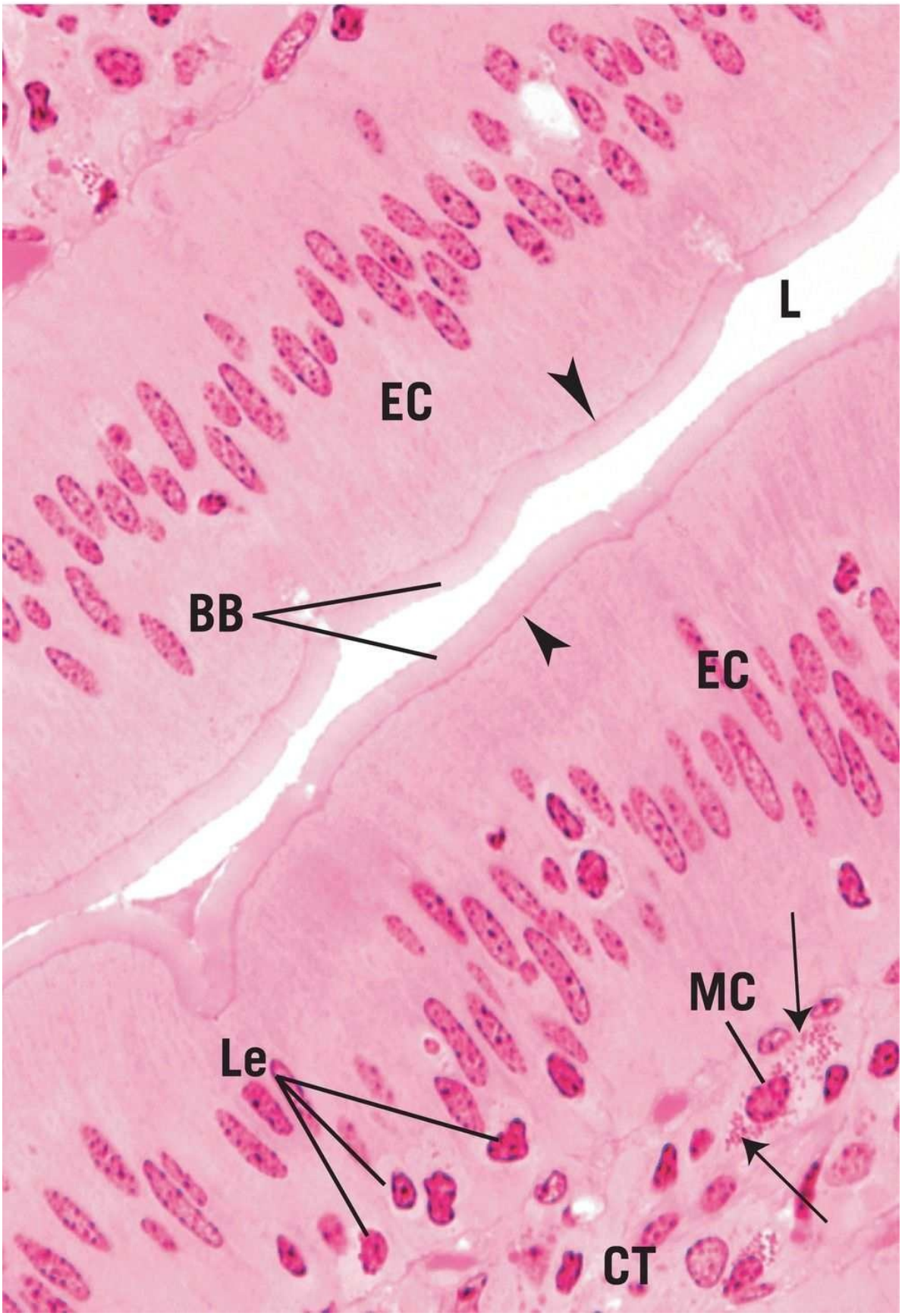
L
EC
BB
EC
MC
Le
CT

FIGURE 2

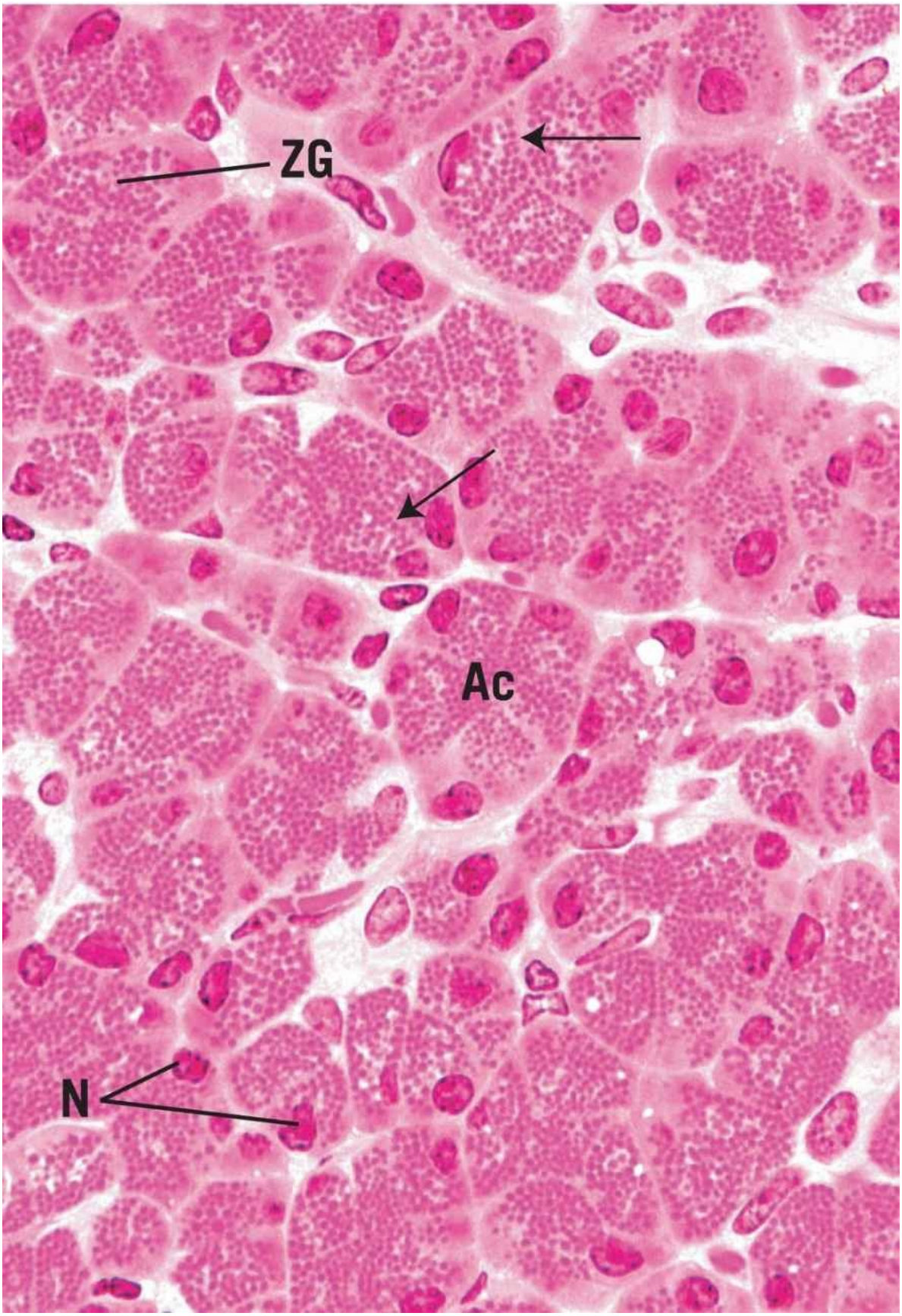
ZG
Ac
N

FIGURE 3

T
N
GC

FIGURE 4

PLATE 1-3 Cell Surface Modifications

FIGURE 1 Brush border. Small intestine. Monkey. Plastic section. ×540.

The cells lining the **lumen** (L) of the small intestine are columnar cells, among which are numerous mucus-producing **goblet cells** (GC). The columnar cells' function is absorbing digested food material along their free, apical surface. To increase their free surface area, the cells possess a **brush border** (BB), which has been demonstrated by electron microscopy to be microvilli—short, narrow, finger-like extensions of plasmalemma-covered cytoplasm. Each microvillus bears a glycocalyx cell coat, which also contains digestive enzymes. The core of the microvillus contains longitudinally arranged actin filaments as well as additional associated proteins.

FIGURE 2 Cilia. Oviduct. Monkey. Plastic section. ×540.

The lining of the oviduct is composed of two types of epithelial cells: bleb-bearing **peg cells** (pc), which probably produce nutritional factors necessary for the survival of the gametes, and pale **ciliated cells** (CC). Cilia (*arrows*) are long, motile, finger-like extensions of the apical cell membrane and cytoplasm that transport material along the cell surface. The core of the cilium, as shown by electron microscopy, contains the axoneme, composed of microtubules arranged in a specific configuration of nine doublets surrounding a central pair of individual microtubules.

FIGURE 3 Short stereocilia. Epididymis. Monkey. Plastic section. ×540.

The lining of the epididymis is composed of tall, columnar **principal cells** (Pi) and short **basal cells** (BC). The principal cells bear long stereocilia (*arrows*) that

protrude into the lumen. It was believed that stereocilia were long, nonmotile, cilia-like structures. However, studies with the electron microscope have shown that stereocilia are actually long microvilli that branch as well as clump with each other. The function, if any, of stereocilia within the epididymis is not known. The lumen is occupied by numerous spermatozoa, whose dark heads (*asterisks*) and pale flagella (*arrowhead*) are clearly discernible. Flagella are very long, cilia-like structures used by the cell for propulsion.

FIGURE 4 Intercellular bridges. Skin. Monkey. Plastic section. ×540.

The epidermis of thick skin is composed of several cell layers, one of which is the stratum spinosum shown in this photomicrograph. The cells of this layer possess short, stubby, finger-like extensions that interdigitate with those of contiguous cells. Before the advent of electron microscopy, these intercellular bridges (*arrows*) were believed to represent cytoplasmic continuities between neighboring cells; however, it is now known that these processes merely serve as regions of desmosome formation (not visible with the light microscope) so that the cells may adhere to each other.

Cell

KEY					
BB	brush border	**GC**	goblet cell	**Pi**	principal cell
BC	basal cell	**L**	lumen		
CC	ciliated cell	**pc**	peg cell		

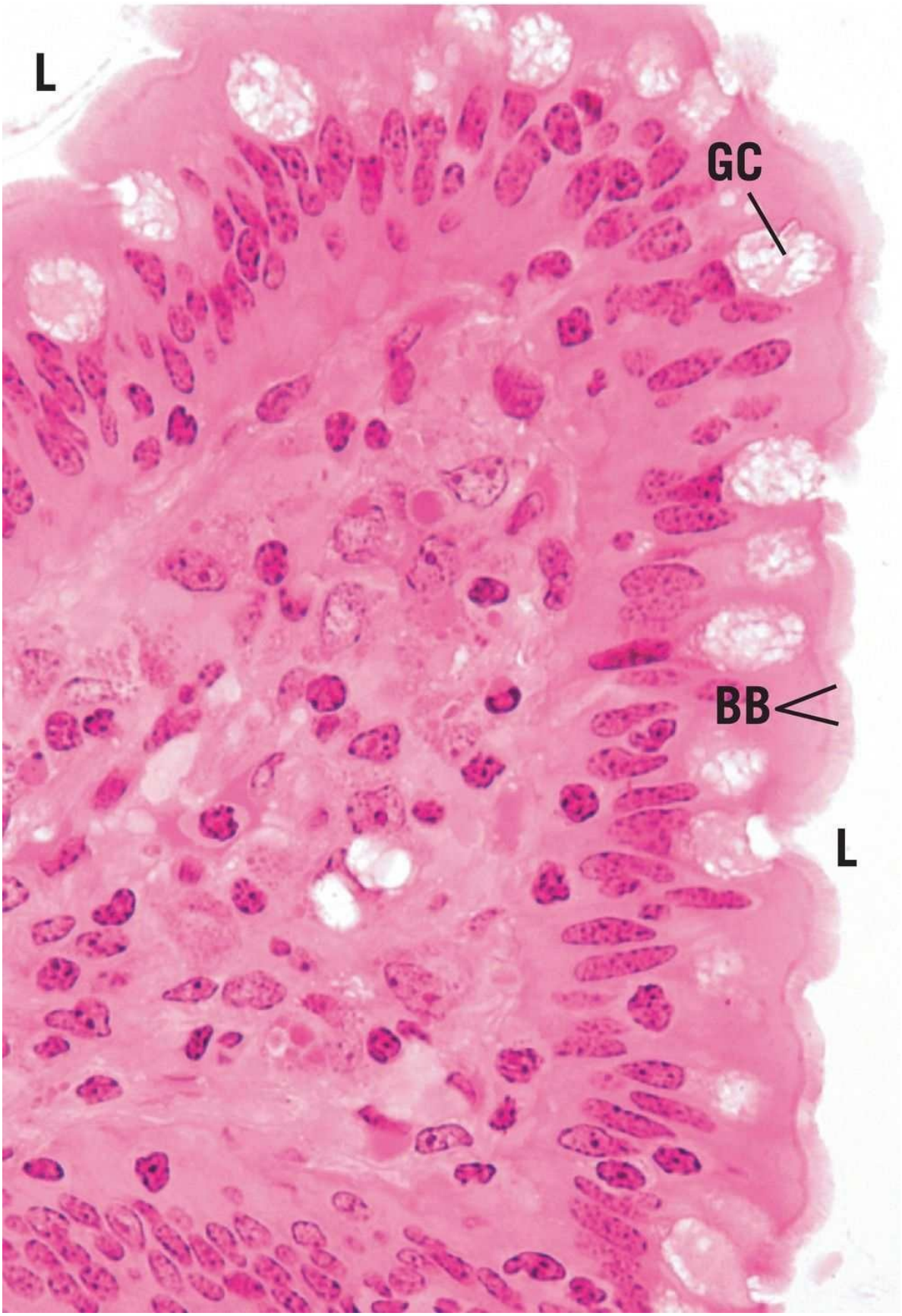
L
GC
BB
L

FIGURE 1

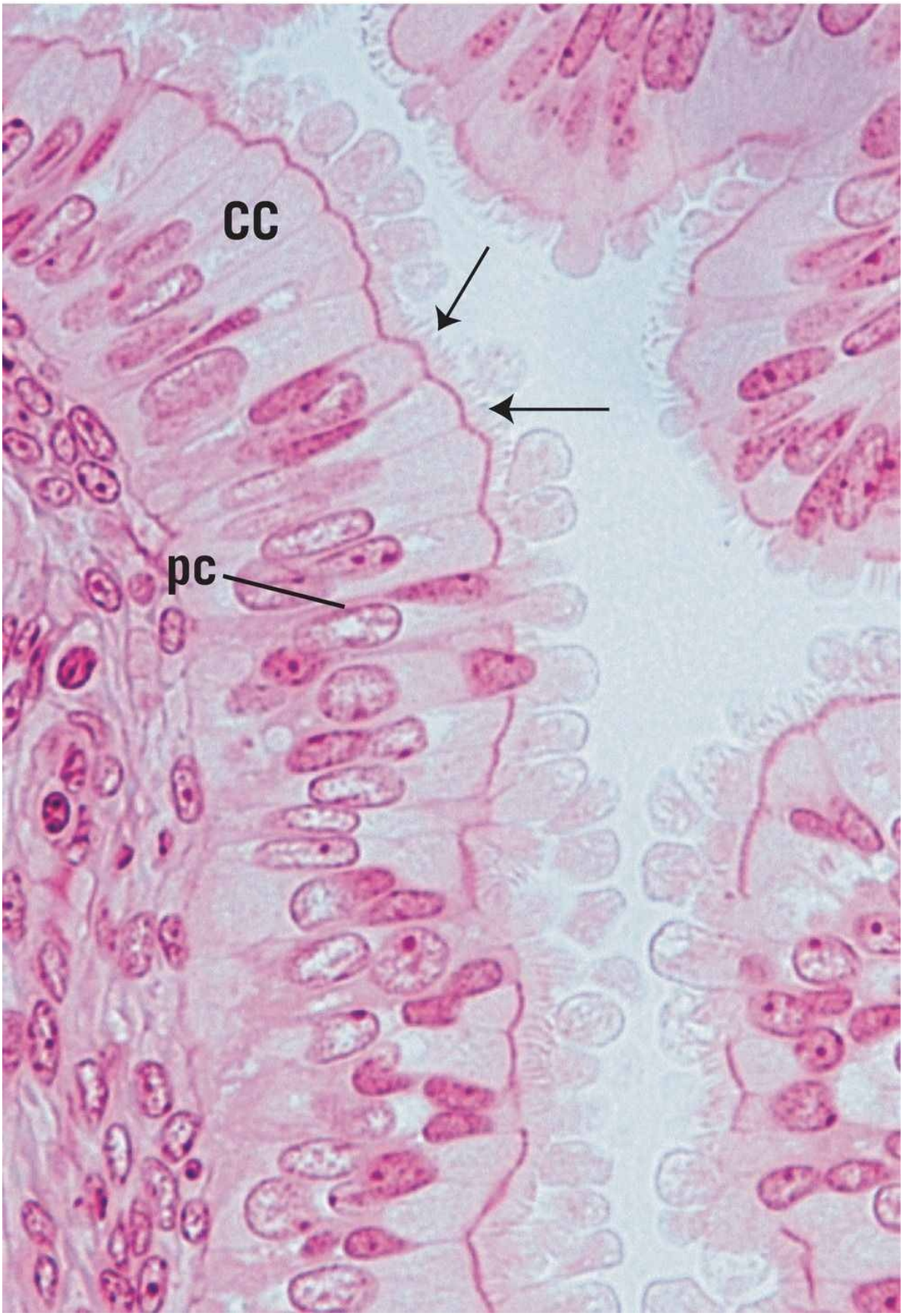
CC
pc

FIGURE 2

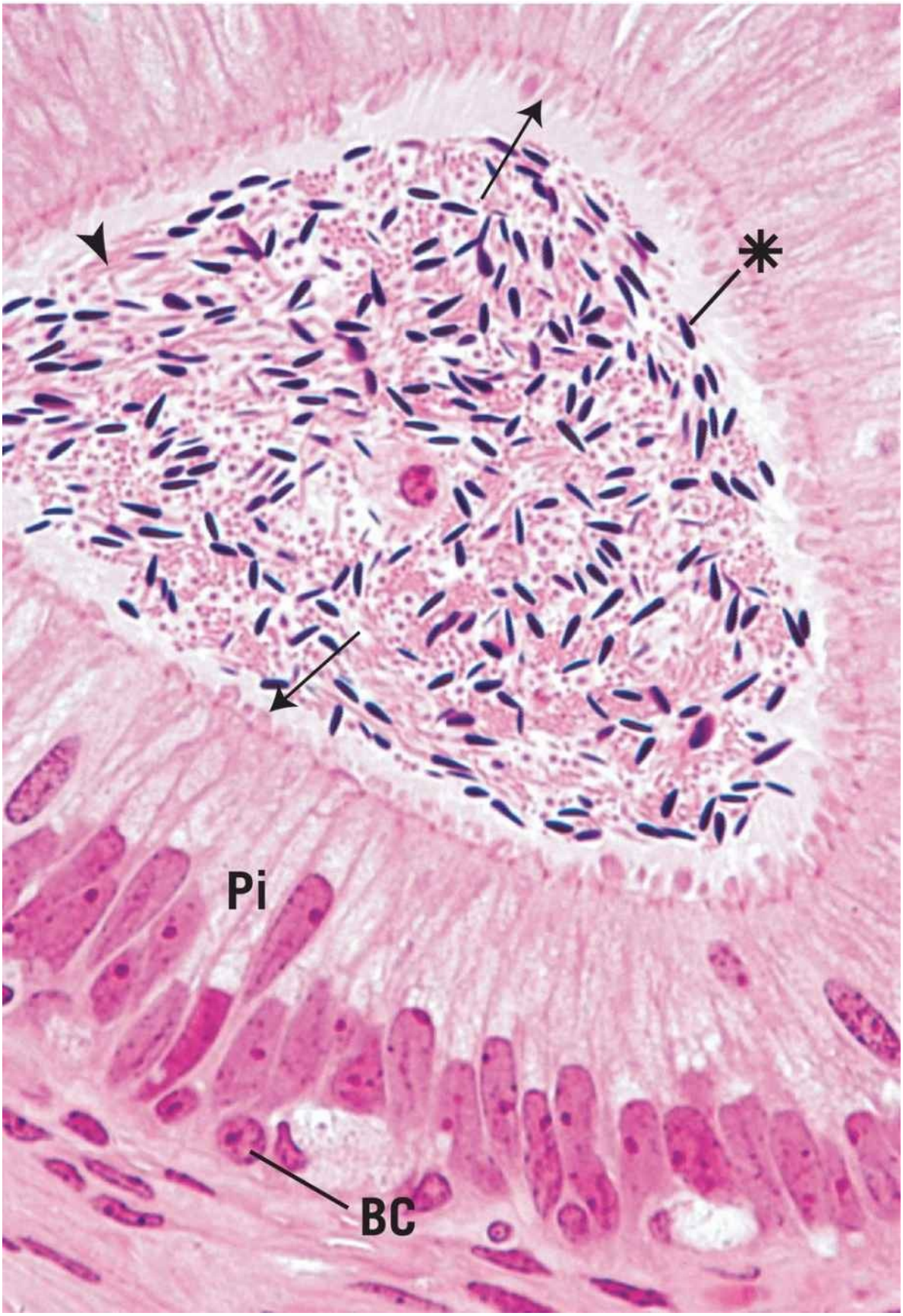
Pi
BC

FIGURE 3

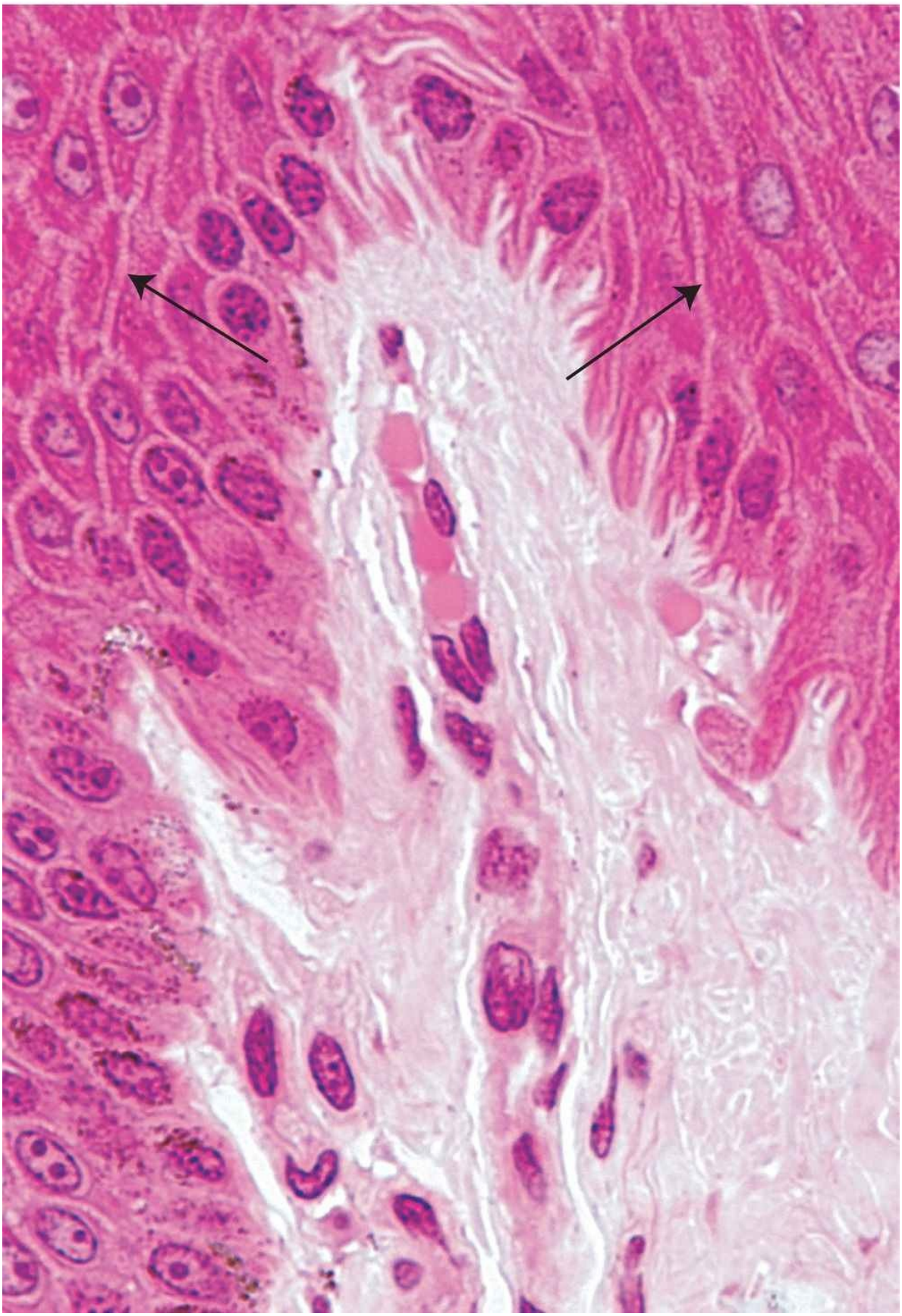

FIGURE 4

PLATE 1-4 Mitosis, Light and Electron Microscopy

FIGURE 1 Mitosis. Whitefish blastula. Paraffin section. ×270.

This photomicrograph of whitefish blastula shows different stages of mitosis. The first mitotic stage, **prophase** (P), displays the short, thread-like chromosomes (*arrow*) in the center of the cell. The nuclear membrane is no longer present. During **metaphase** (M), the chromosomes line up at the equatorial plane of the cell. The chromosomes begin to migrate toward the opposite poles of the cell in early **anaphase** (A) and proceed farther and farther apart as anaphase progresses (*arrowheads*). Note the dense regions, **centrioles** (c), toward which the chromosomes migrate.

FIGURE 2 Mitosis. Whitefish blastula. Paraffin section. ×540.

During the early telophase stage of mitotic division, the **chromosomes** (Ch) have reached the opposite poles of the cell. The cell membrane constricts to separate the cell into the two new daughter cells, forming a cleavage furrow (*arrowheads*). The spindle apparatus is visible as parallel, horizontal lines (*arrow*) that eventually form the midbody. As telophase progresses, the two new daughter cells will uncoil their chromosomes and the nuclear membrane and nucleoli will become reestablished.

FIGURE 3 Mitosis. Mouse. Electron microscopy. ×9,423.

Neonatal tissue is characterized by mitotic activity, in which numerous cells are in the process of proliferation. Observe that the interphase **nucleus** (N) possesses a typical **nuclear envelope** (NE), perinuclear chromatin (*asterisk*), nucleolus, and nuclear pores. A cell that is undergoing the mitotic phase of the cell cycle loses its nuclear membrane and nucleolus, whereas its **chromosomes** (Ch) are quite visible. These chromosomes are no longer lined up at the equatorial plate

but are migrating to opposite poles, indicating that this cell is in the early- to mid-anaphase stage of mitosis. Observe the presence of cytoplasmic organelles, such as mitochondria, rough endoplasmic reticulum, and Golgi apparatus.

KEY

A	anaphase	**M**	metaphase	**P**	prophase
c	centriole	**N**	nucleus		
Ch	chromosome	**NE**	nuclear envelope		

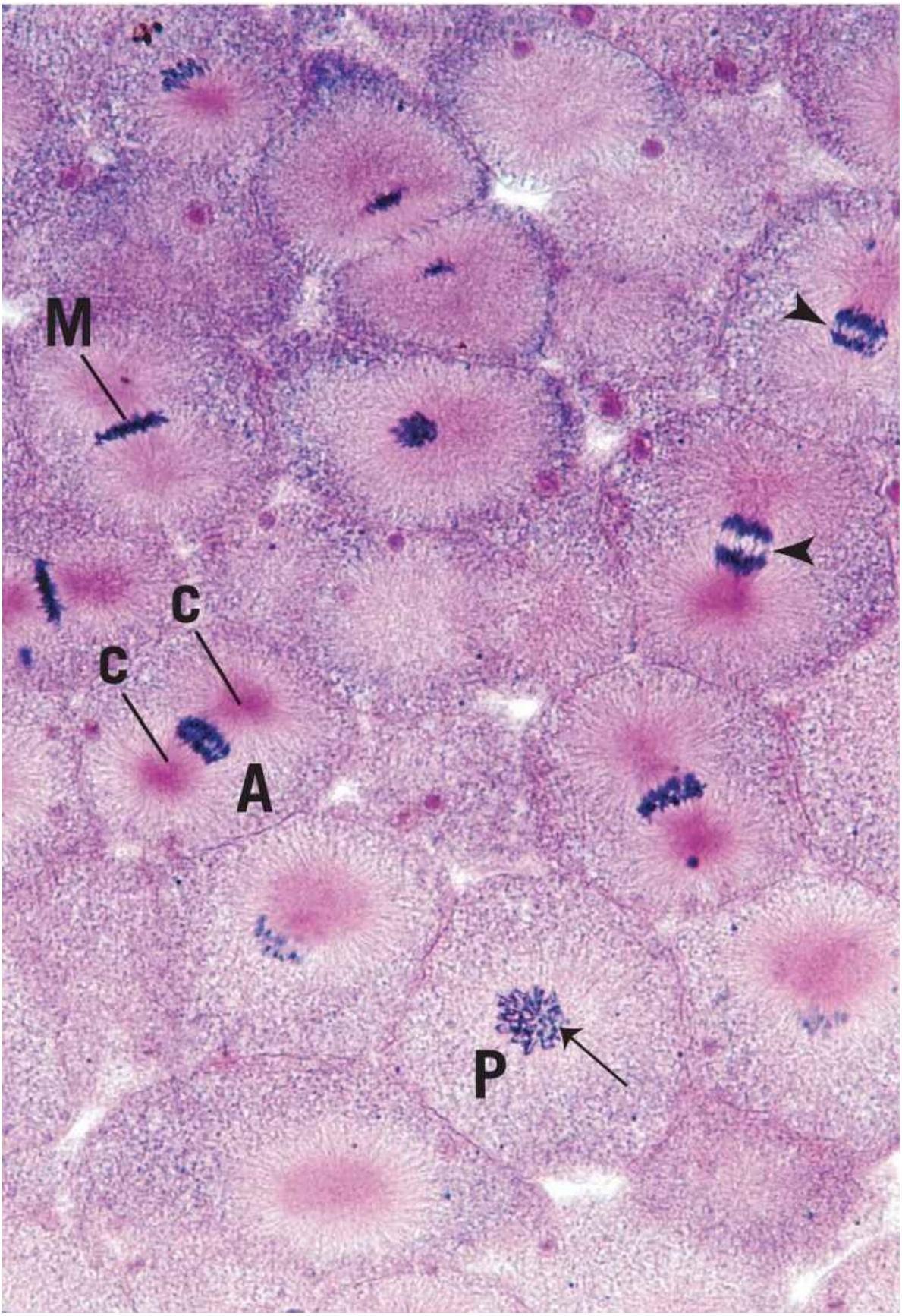
M
C
C
A
P

FIGURE 1

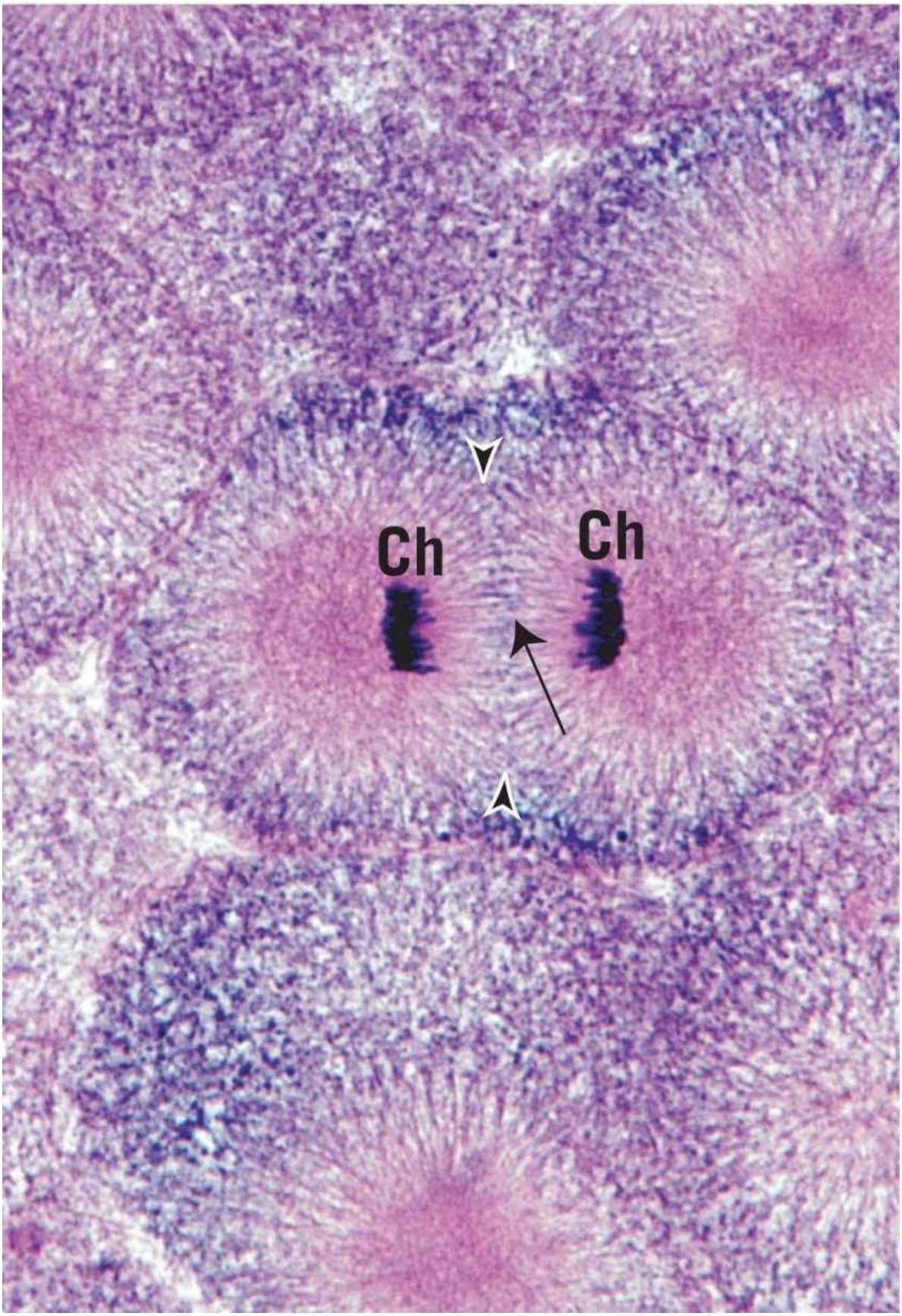
Ch
Ch

FIGURE 2

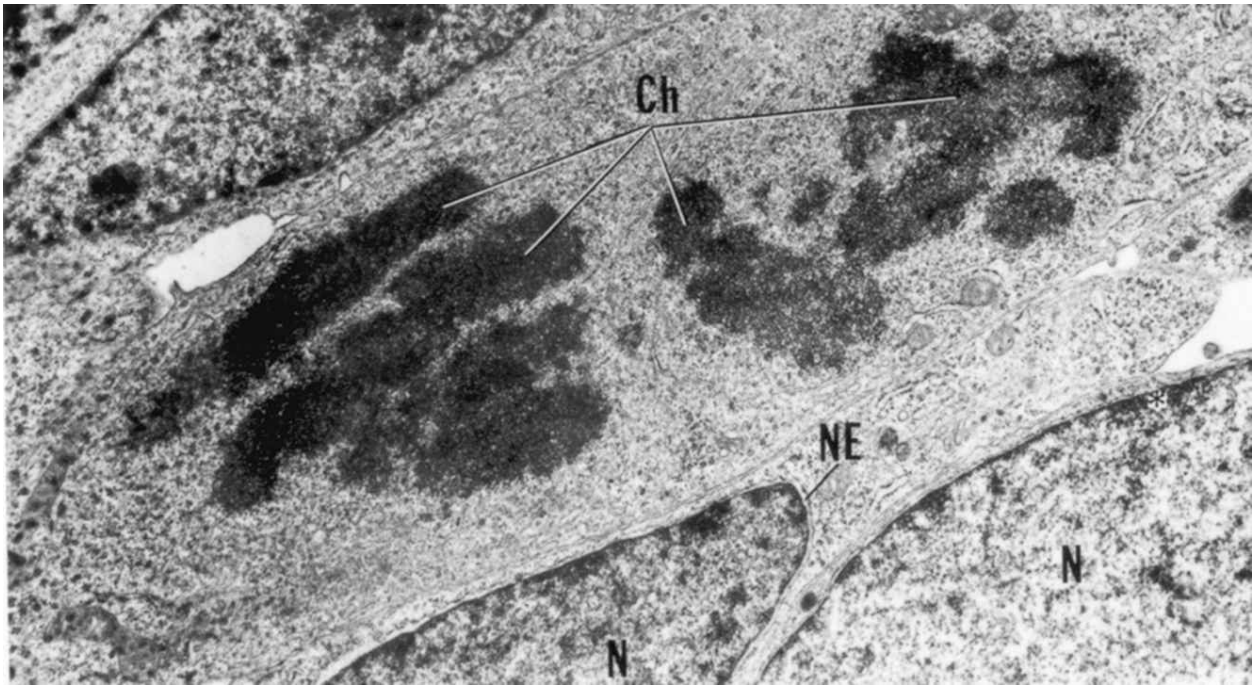

FIGURE 3

PLATE 1-5 Typical Cell, Electron Microscopy

FIGURE 1 Typical cell. Pituitary. Rat. Electron microscopy. ×8,936.

The gonadotrophs of the pituitary gland provide an excellent example of a typical cell because they house many of the cytoplasmic organelles possessed by most cells. The cytoplasm is limited by a cell membrane (*arrowheads*) that is clearly evident, especially where it approximates the plasmalemma of the adjacent electron-dense cells. **Mitochondria** (m) are not numerous but are easily recognizable, especially in longitudinal sections, because their cristae (*arrows*) are arranged in a characteristic fashion. Because this cell actively manufactures a secretory product that must be packaged and delivered outside of the cell, it possesses a well-developed **Golgi apparatus** (GA), positioned near the **nucleus** (N). Observe that the Golgi is formed by several stacks of flattened membranes. Additionally, this cell is well endowed with **rough endoplasmic reticulum**,

indicating active protein synthesis. The cytoplasm also displays secretory products (*asterisks*), which are transitory inclusions.
The nucleus is bounded by the typical **nuclear envelope** (NE), consisting of a ribosome-studded outer nuclear membrane and an inner nuclear membrane. The peripheral chromatin and chromatin islands are clearly evident, as is the **nucleolus-associated chromatin** (NC). The clear area within the nucleus is the nucleoplasm representing the fluid component of the nucleus. The **nucleolus** (n) presents a sponge-like appearance composed of electron-lucent and electron-dense materials, suspended free in the nucleoplasm. The electron-dense region is composed of the pars granulosa and the pars fibrosa, whereas the electron-lucent region is probably the nucleoplasm in which the nucleolus is suspended. (From Stokreef JC, Reifel CW, Shin SH. A possible phagocytic role for folliculo-stellate cells of anterior pituitary following estrogen withdrawal from primed male rats. Cell Tissue Res 1986;243:255–261.)

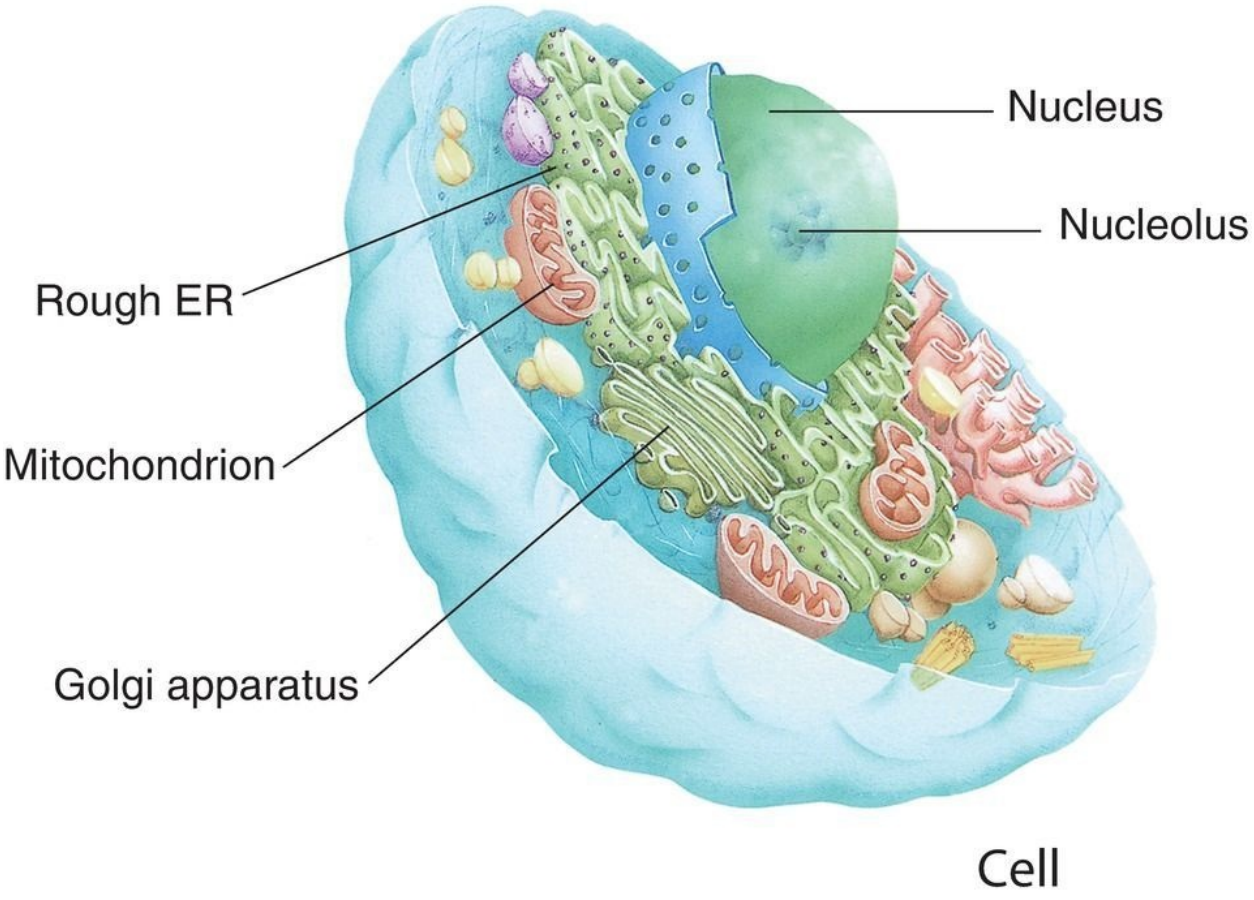

KEY

GA	Golgi apparatus	**n**	nucleolus	**NE**	nuclear envelope
m	mitochondrion	**NC**	nucleolus-associated chromatin	**rER**	rough endoplasmic reticulum
N	nucleus				

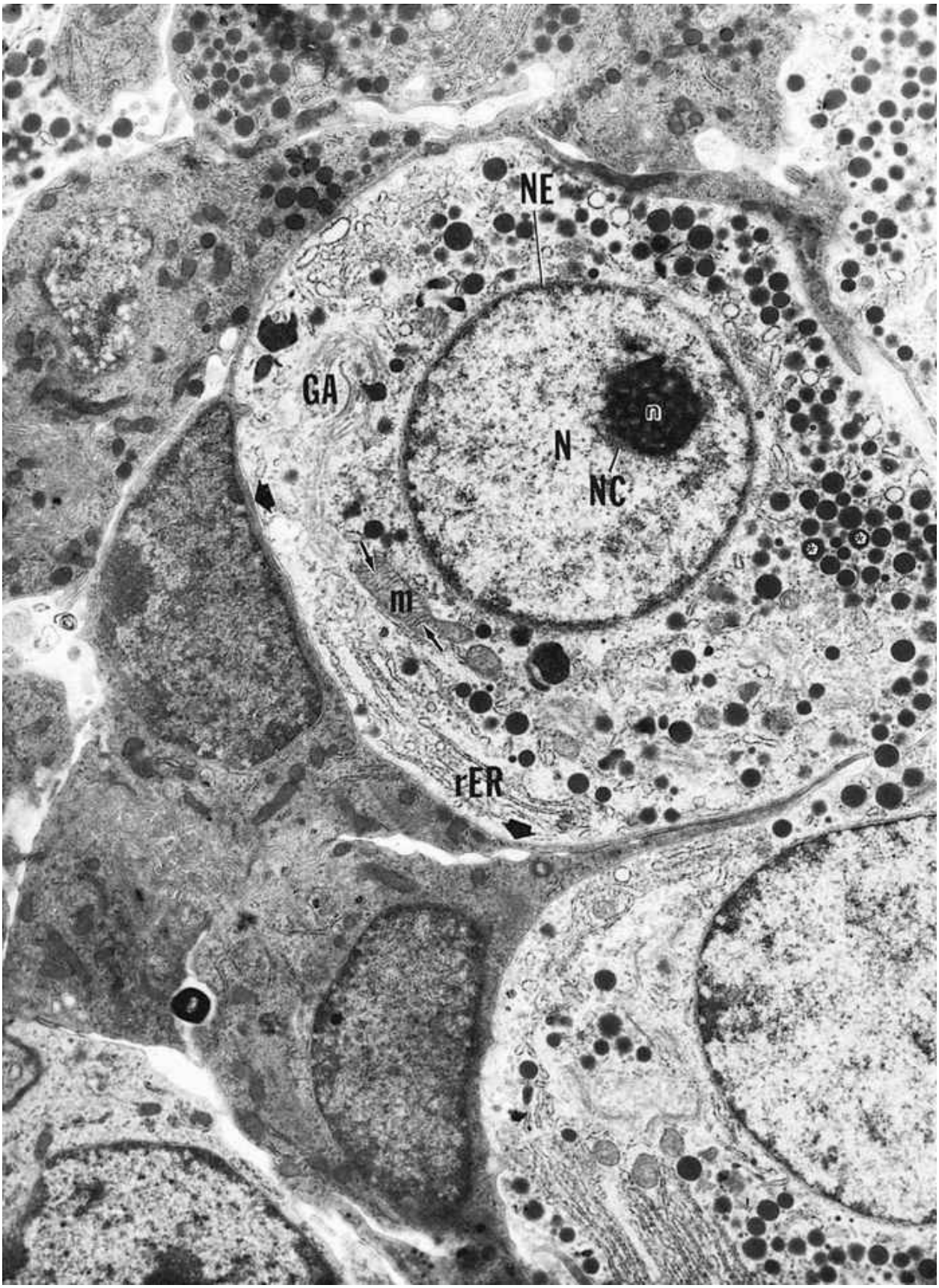
NE
GA
n
N
NC
m
rER

FIGURE 1

PLATE 1-6 Nucleus and Cytoplasm, Electron Microscopy

FIGURE 1 Nucleus and cytoplasm. Liver. Mouse. Electron microscopy. ×44,265.

The **nucleus** (N) displays its nucleoplasm and **chromatin** (c) to advantage in this electron micrograph. Note that the inner (*arrowheads*) and outer (*double arrows*) membranes of the nuclear envelope fuse to form **nuclear pores** (NP). The rough endoplasmic reticulum is richly endowed by **ribosomes** (r). Note the presence of numerous **mitochondria** (m), whose double membrane and **cristae** (Cr) are quite evident.

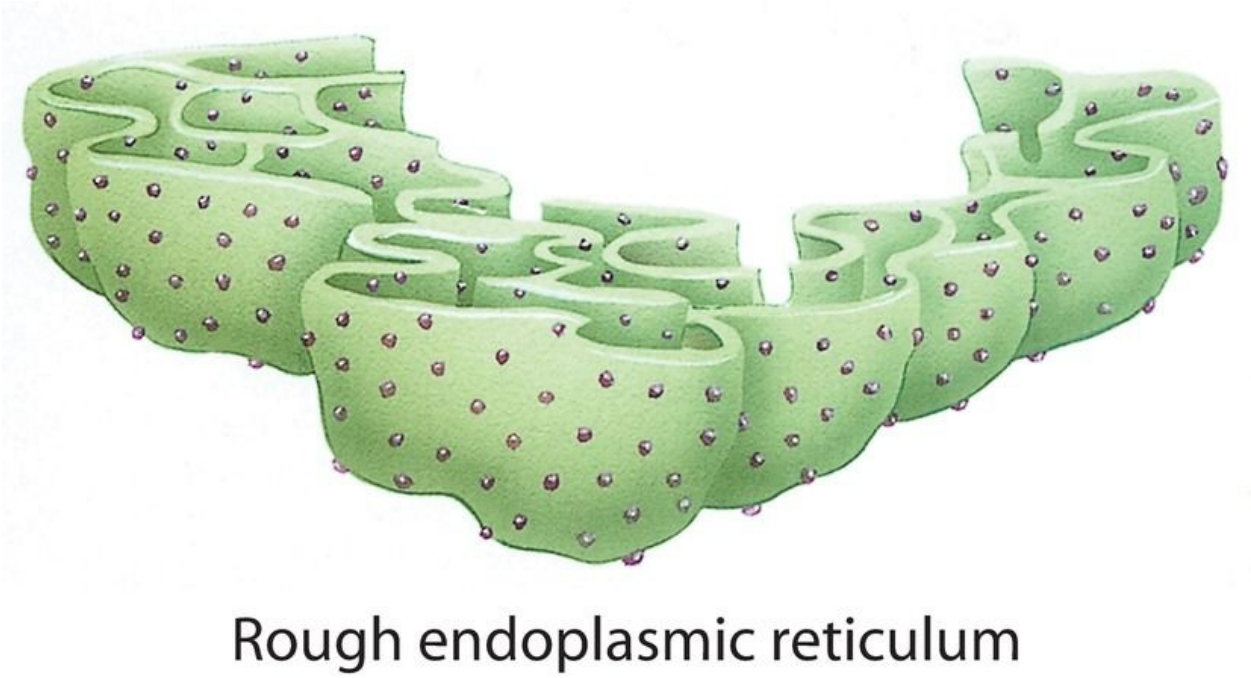

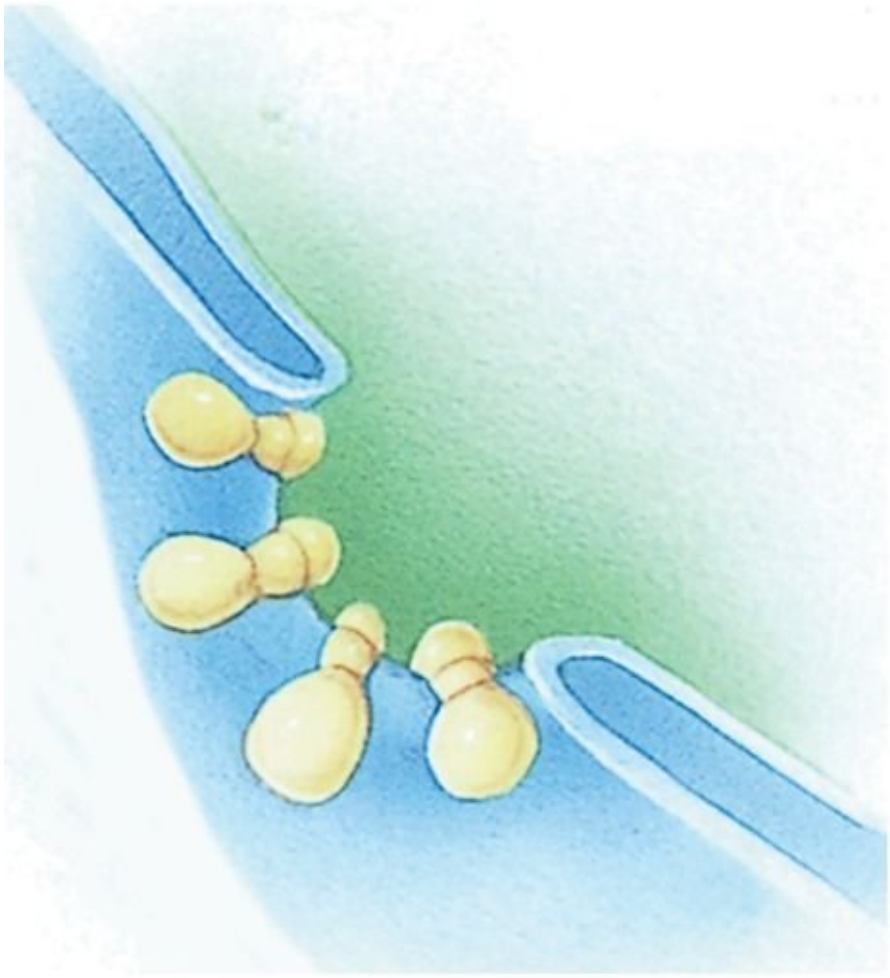

Nuclear pore complex

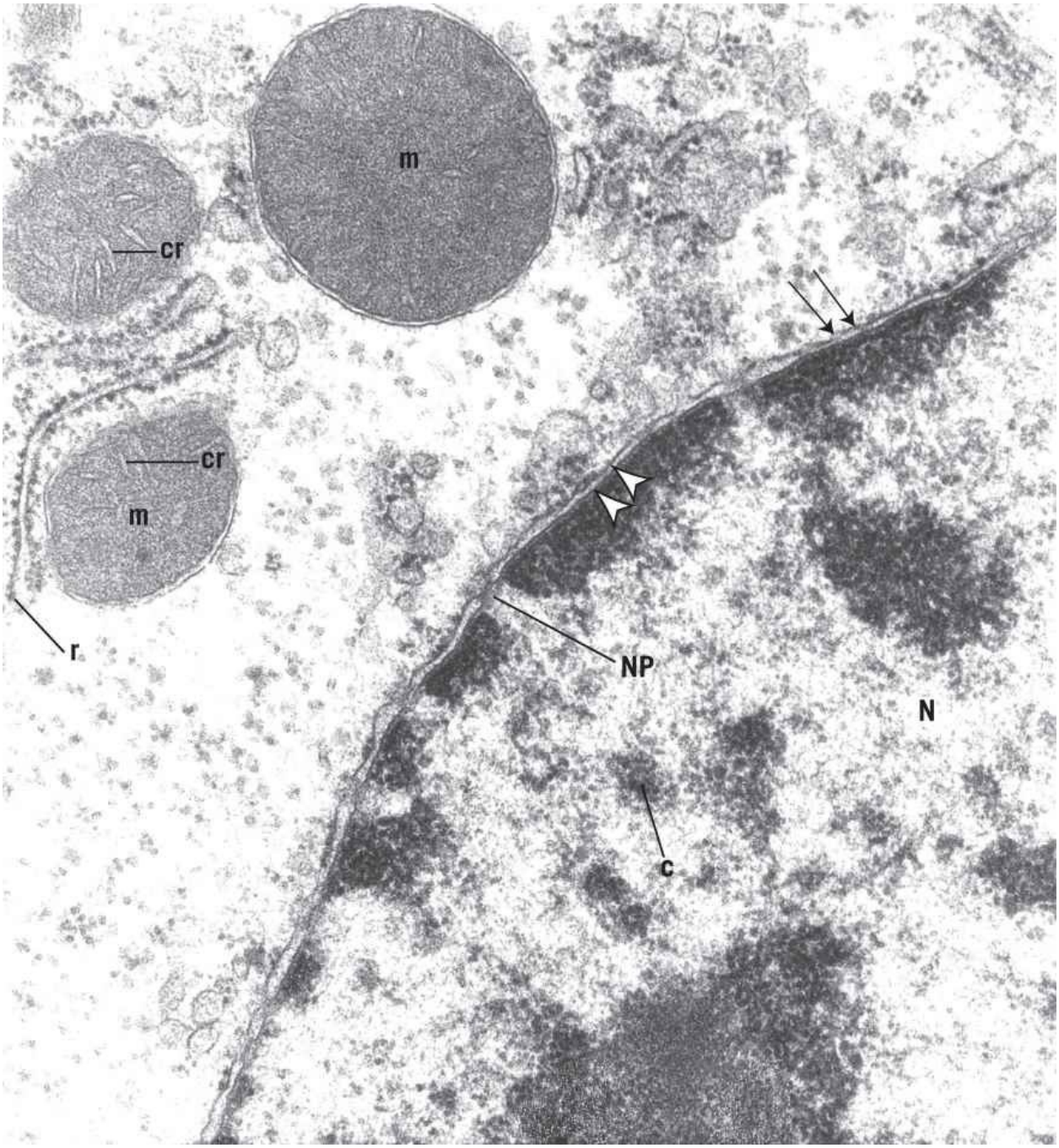

FIGURE 1

PLATE 1-7 Nucleus and Cytoplasm, Electron Microscopy

FIGURE 1 Nucleus and cytoplasm. Liver. Mouse. Electron

microscopy. ×20,318.

This electron micrograph of a liver cell displays the **nucleus** (N), with its condensed **chromatin** (c), as well as many cytoplasmic organelles. Note that the **mitochondria** (m) possess electron-dense matrix granules (*arrows*) scattered in the matrix of the intercristal spaces. The perinuclear area presents the **Golgi apparatus** (GA), which is actively packaging material in **condensing vesicles** (CV). The **rough endoplasmic reticulum** is obvious due to its **ribosomes** (R), whereas the **smooth endoplasmic reticulum** is less obvious.

Mitochondrion

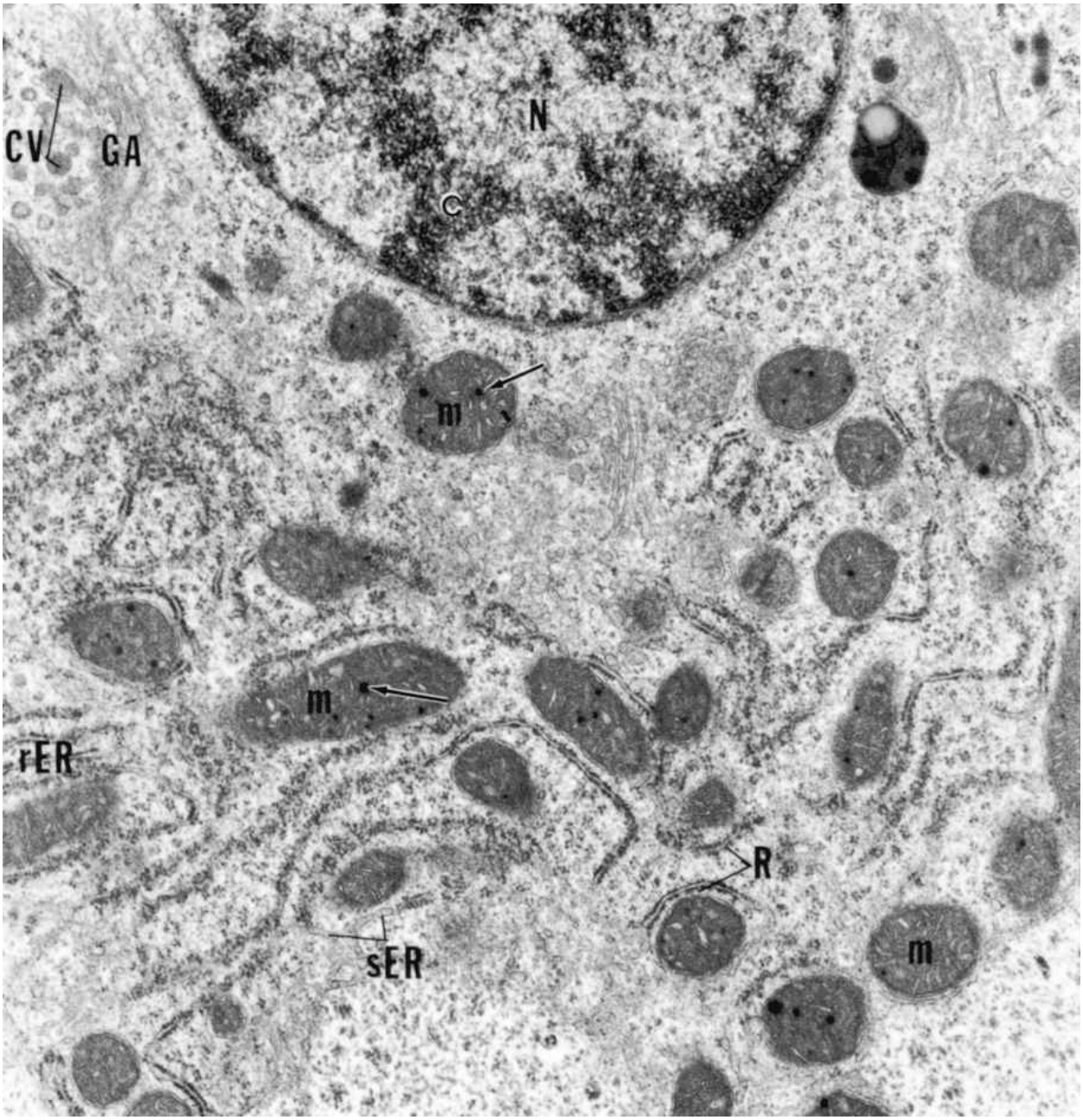

FIGURE 1

PLATE 1-8 Golgi Apparatus, Electron Microscopy

FIGURE 1 Golgi apparatus. Mouse. Electron microscopy. ×28,588.

The extensive Golgi apparatus of this secretory cell presents several flattened membrane-bound **cisternae** (Ci), stacked one on top of the other. The convex face (*cis* face) (ff) receives **transfer vesicles** (TV) derived from the rough endoplasmic reticulum. The concave, ***trans*-Golgi network** (mf) releases **condensing vesicles** (CV), which house the secretory product. (From Gartner LP, Seibel W, Hiatt JL, et al. A fine-structural analysis of mouse molar odontoblast maturation. Acta Anat (Basel) 1979;103:16–33.)

Golgi apparatus

Mitochondrion

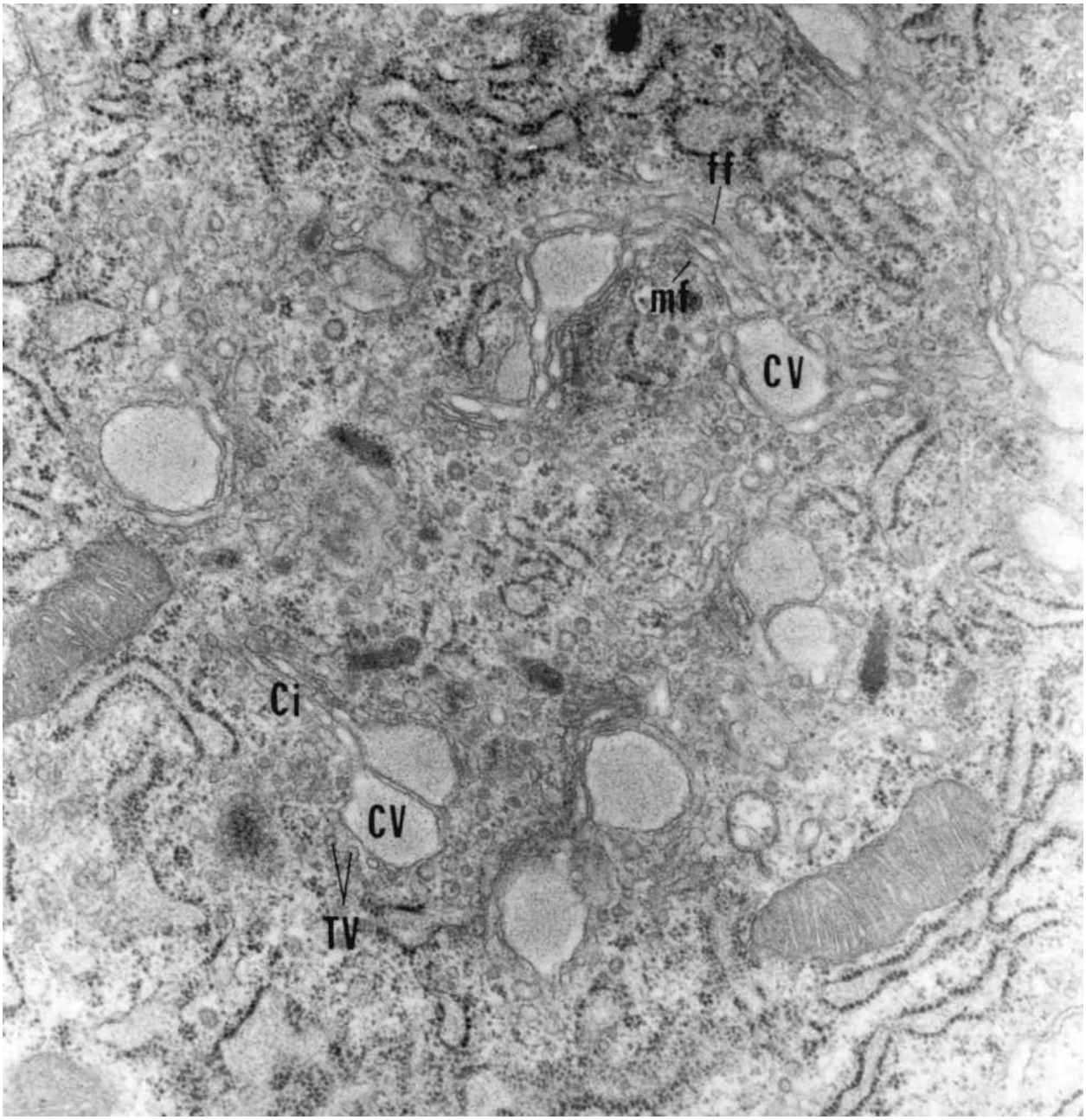

FIGURE 1

PLATE 1-9 Mitochondria, Electron Microscopy

FIGURE 1 Mitochondria. Electron microscopy. ×69,500.

The basal aspect of this cell presents several mitochondria. The outer membrane

of each mitochondrion is smooth, whereas its inner membrane is folded to form **cristae** (Cr) as is evident in the longitudinally sectioned mitochondrion.

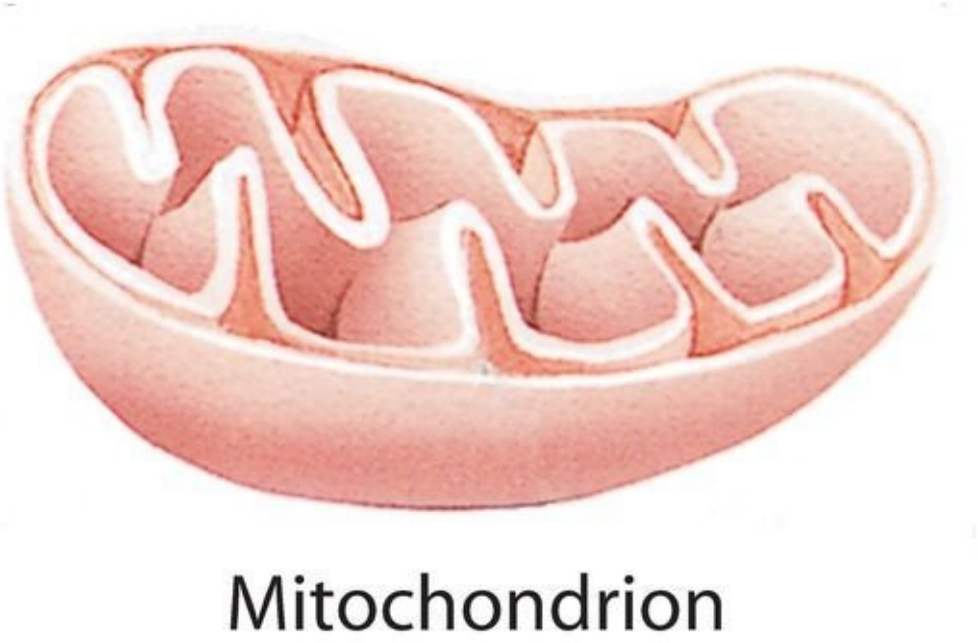

Mitochondrion

FIGURE 1

CHAPTER 2

EPITHELIUM AND GLANDS

CHAPTER OUTLINE

GRAPHICS

Graphic 2-1	Junctional Complex p. 42
Graphic 2-2	Salivary Gland p. 43

TABLES

Table 2-1	Classification of Epithelia p. 36
Table 2-2	Exocrine Gland Characteristics p. 36

PLATES

Plate 2-1	Simple Epithelia and Pseudostratified Epithelium p. 44
Figure 1	Simple squamous epithelium. Kidney
Figure 2	Simple squamous and simple cuboidal epithelia
Figure 3	Simple columnar epithelium
Figure 4	Pseudostratified columnar epithelium
Plate 2-2	Stratified Epithelia and Transitional Epithelium p. 46
Figure 1	Stratified cuboidal epithelium
Figure 2	Stratified squamous nonkeratinized epithelium
Figure 3	Stratified squamous keratinized epithelium. Skin
Figure 4	Transitional epithelium. Bladder
Plate 2-3	Pseudostratified Ciliated Columnar Epithelium, Electron Microscopy (EM) p. 48
Figure 1	Pseudostratified ciliated columnar epithelium. Trachea (EM)
Plate 2-4	Epithelial Junctions, Electron Microscopy (EM) p. 50
Figure 1	Epithelial junction (EM)
Figure 2	Epithelial junction. Zonula occludens. Human (EM)
Plate 2-5	Glands p. 52
Figure 1	Goblet cells. Ileum
Figure 2	Goblet cells. Ileum
Figure 3	Sebaceous gland. Scalp
Figure 4	Eccrine sweat glands. Skin
Plate 2-6	Glands p. 54
Figure 1	Compound tubuloacinar (alveolar) serous gland. Pancreas
Figure 2	Compound tubuloacinar (alveolar) mucous gland. Soft palate
Figure 3	Compound tubuloacinar (alveolar) mixed gland. Sublingual gland
Figure 4	Compound tubuloacinar (alveolar) mixed gland. Submandibular gland

Review Plate 2-1 p. 56

Figure 1	Stratified squamous keratinized epithelium. Human glabrous skin. Paraffin
Figure 2	Trachea. Monkey l.s. Paraffin section
Figure 3	Sebaceous gland. Human glabrous skin. Paraffin section
Figure 4	Pancreas including an islet of Langerhans. Human. Paraffin section

Epithelium is one of the four basic tissues of the body and is derived from all three germ layers. It is composed of very closely packed, contiguous cells, with very little or no extracellular material in the extracellular spaces. Epithelia either

form membranes that are represented as sheets covering the body surface and lining its internal surface or form secretory elements known as glands. Almost always, epithelia and their derivatives are separated from underlying or surrounding connective tissues by a thin, noncellular layer, the **basement membrane** (**basal membrane**). This is usually composed of two regions, the epithelially derived **basal lamina** and the connective tissue–derived **lamina reticularis**.

Viewed with the light microscope, the narrow acellular structure interposed between an epithelium and the underlying connective tissue is known as the basement membrane. The same structure, when viewed with the electron microscope, has been resolved to have three components, lamina lucida, lamina densa (both manufactured by epithelial cells), and lamina reticularis (manufactured by cells of connective tissue). The two epithelially derived components are collectively known as the basal lamina. Recently, some investigators have questioned the presence of the lamina lucida, and some suggest that it is an artifact of fixation. Additionally, some authors have stopped using the term basement membrane and substituted the term basal lamina for both light and electron microscopic descriptions. In this Atlas, we continue to use basement membrane for light microscopic and basal lamina for electron microscopic descriptions. Moreover, certain cells, such as muscle cells and Schwann cells, invest themselves with an acellular material that resembles a basal lamina, and that will be referred to as an external lamina.

Epithelium

Epithelial Membranes

Epithelial membranes are avascular, deriving their nutrients by diffusion from blood vessels in the adjacent connective tissues. These membranes can

- cover a surface,
- line a cavity, or
- line a tube.

Surfaces covered may be dry, as the outer body surface, or wet, as the

covering of the ovary. However, all lining epithelia have a wet surface (e.g., those lining the body cavities, blood vessels, and gastrointestinal tract). Membranes that line serous body cavities are referred to as **mesothelia**, whereas those lining blood and lymph vessels and the chambers of the heart are known as **endothelia**.

Epithelial membranes are classified according to the shape of the most superficial cell layer as observed when sectioned perpendicular to the exposed surface of the membrane. Therefore, the epithelium may be **squamous** (flat), **cuboidal**, or **columnar** in shape. Moreover, the number of cell layers composing the epithelium also determines its classification, in that

- a single layer of cells constitutes a **simple epithelium**,
- whereas two or more layers of cells are referred to as a **stratified epithelium** (Table 2-1).

Table 2-1 Classification of Epithelia

Type	Surface Cell Shape	Examples (Some)
Simple		
Simple squamous	Flattened	Lining blood and lymphatic vessel walls (endothelium) and pleural and abdominal cavities (mesothelium)
Simple cuboidal	Cuboidal	Lining ducts of most glands
Simple columnar	Columnar	Lining much of digestive tract and gall bladder
Pseudostratified	All cells rest on basement membrane with only some reaching the surface. Cells that reach the surface are columnar.	Lining of nasal cavity, trachea, bronchi, and epididymis
Stratified		
Stratified squamous (nonkeratinized)	Flattened (with nuclei)	Lining mouth, esophagus, and vagina
Stratified squamous (keratinized)	Flattened (without nuclei)	Epidermis of the skin
Stratified cuboidal	Cuboidal	Lining ducts of sweat glands
Stratified columnar	Columnar	Conjunctiva of eye, lining some large excretory ducts
Transitional	Large dome-shaped cells when bladder is empty and flattened when bladder is distended	Lining renal calyces, renal pelvis, ureter, urinary bladder, and proximal portion of urethra

In a simple epithelium, all of the cells contact the basement membrane and reach the free surface. In **pseudostratified epithelia** (which may or may not possess cilia or stereocilia), all of the cells contact the basement membrane, although some cells are much shorter than others and do not reach the free surface. Therefore, this is a simple epithelium that *appears* to be stratified.

Stratified squamous epithelium may be

- **keratinized**,
- **nonkeratinized**, or even
- **parakeratinized**.

Since stratified squamous epithelium is the thickest of the epithelia, as a barrier, it affords the greatest protection of the body from the external milieu. To enhance this protection, stratified squamous epithelium may possess an outer surface composed of dying or dead epithelial cells; the epithelium then is known as parakeratinized or keratinized, respectively. The stratified epithelium lining much of the urinary tract is known as **transitional epithelium**; its free surface is characterized by large, dome-shaped cells (Table 2-1).

Epithelial cell membranes are frequently specialized. Their free surface may form **microvilli** (**brush border, striated border**), **cilia**, or **stereocilia**. The lateral cell membranes maintain various types of intercellular junctions between contiguous cells, namely, **zonulae occludentes**, **zonulae adherentes**, **maculae adherentes**, and **gap junctions**. The basal cell membrane forms

hemidesmosomes, maintaining the cell's attachment to the basement membrane (Graphic 2-1).

Epithelial membranes possess numerous functions that include

- protection from mechanical abrasion, chemical penetration, and bacterial invasion;
- reduction of friction;
- absorption of nutrients as a result of its polarized cells that are capable of performing vectorial functions;
- secretion;
- excretion of waste products;
- synthesis of various proteins, enzymes, mucins, hormones, and a myriad of other substances;
- receiving sensory signals from the external (or internal) milieu;
- **forming glands** whose function is **secreting** enzymes, hormones, lubricants, or other products; and
- movement of material along the epithelial sheet (such as mucus along the respiratory tract) by the assistance of cilia.

Glands

Most glands are formed during embryonic development by epithelial downgrowth into the surrounding connective tissue.

- Glands that deliver their secretions onto the epithelial surface do so via ducts and are known as **exocrine glands**.
- Glands that do not maintain a connection to the outside (ductless) and whose secretions enter the vascular system for delivery are known as **endocrine glands** (see Chapter 10).

The secretory cells of a gland are referred to as its **parenchyma** and are separated from surrounding connective tissue and vascular elements by a basement membrane.

- Exocrine glands are classified according to various parameters, for example, morphology of their functional units, branching of their ducts, types of secretory products that they manufacture, and the method whereby their component cells release secretory products (Table 2-2).
- The classification of endocrine glands is much more complex, but,

morphologically, their secretory units either are composed of **follicles** or are arranged in **cords** and clumps of cells (see Graphic 10-2).

Table 2-2 Exocrine Gland Characteristics

Cellular Composition	Example
Unicellular (single cell)	Goblet cell
Multicellular (more than one cell)	Submandibular gland
Duct Form	**Example**
Simple (unbranched)	Parotid gland
Compound (branched)	Mammary gland
Type of Secretion	**Example**
Serous (watery)	Parotid gland
Mucus (viscous)	Palatal glands
Mixed (serous and mucus)	Sublingual gland
Mode of Secretion	**Example**
Merocrine (only secretory product released)	Parotid gland
Apocrine (secretory product along with a portion of cell cytoplasm)	Lactating mammary gland
Holocrine (cell dies and becomes the secretion)	Sebaceous gland

Histophysiology

I. EPITHELIUM

Epithelial cells may present specializations along their various surfaces. These surfaces are **apical** (microvilli, stereocilia, cilia, and flagella), **lateral or basolateral** (junctional complexes, zonula occludens, zonula adherens, macula adherens, and gap junctions), and **basal** (hemidesmosomes and basal lamina).

A. Apical Surface Modifications

Microvilli are closely spaced, finger-like extensions of the cell membrane that are employed to increase the surface area of those cells that function in absorption and secretion. Dense clusters of microvilli are evident in light micrographs, as a **striated** or **brush border**. The core of each microvillus possesses a cluster of 25 or so microfilaments (actin filaments) that are embedded in **villin** at the tip of the microvillus and are anchored to **intermediate filaments**, **actin filaments**, and **spectrin** in the terminal web of the cell. The actin filaments are linked to each other by proteins specialized in binding to actin filaments, namely, **fimbrin, espin,** and **fascin**. Moreover, the actin filaments are also tethered to the membrane of the microvillus by **calmodulin** and **myosin I**. Where the actin filaments are anchored in the terminal web, **myosin II** and **tropomyosin** molecules abound, and these assist in the spreading of the microvilli apart to increase the intervillar spaces and facilitate absorption or secretion.

Stereocilia are located in the epididymis, as well as in a few limited regions of the body. They were named cilia because of their length; however, electron micrography proved them to be elongated microvilli whose functions are, as yet, unknown. The core of these stereocilia is composed of actin filaments that are bound to one another by **fimbrin** and to the membrane of the stereocilia by **villin** and **ezrin (villin-2)**.

Cilia are elongated (7 to 10 μm long and 0.2 μm in diameter), motile, plasmalemma-covered extensions of the cytoplasm that move material along the apical cell surface. Each cilium arises from a structure known as the **basal body** that resembles a centriole in that it is composed of 9 microtubule triplets. The core of the cilium, known as the **axoneme**, is composed of nine pairs of peripheral microtubules (**doublets**) and two single, centrally placed microtubules (**singlets**). Each doublet is composed of a complete microtubule, **microtubule A**, consisting of 13 protofilaments and a **microtubule B**, composed of only 10 protofilaments. Microtubule A shares three of its protofilaments with microtubule B. The two singlets are surrounded by a **central sheet**, composed of an elastic material, and each doublet is attached to the central sheet by a **radial spoke**, also composed of an elastic material. Moreover, **nexin bridges**, again

composed of an elastic material, bind adjacent doublets to each other. Microtubules of the doublets possess **dynein arms** with *ATPase activity*, which functions in energizing ciliary motion. These dynein arms form two rows and are located along the entire length of the A subunit resembling a centipede, and they project toward the B subunit of the adjacent doublet. The dynein arms hydrolyze ATP and utilize the energy released to "climb" the adjacent B subunit, thus causing the cilium to bend thereby stretching the intricate group of elastic material of the axoneme. Once the dynein arms release their hold on the adjacent B subunit, the stretched elastic material returns to its resting length (without the requirement of energy consumption) and "snaps" the cilium back into its previous upright position. The whip-like motion of the cilium thus propels material on the surface of the cilium. In order to protect the cilium from bending too far, a somewhat rigid protein rod, composed of **tektin**, is nestled against each doublet reinforcing it and reducing its flexibility.

Substances to be transported are known as **cargo** and they travel in both directions between the cilium and the cytoplasm via **anterograde** (toward the ciliary tip) and **retrograde** (toward the basal body) **intraciliary transport**. The cargo is transported by **raft proteins** propelled toward the ciliary tip by **kinesin-2** and in the opposite direction by **dynein-2** using the surface of the axoneme's microtubules that face the plasmalemma of the cilium so as not to interfere with the functions of the dynein arms. The entire process of intraciliary transport relies on **intestinal cell kinase**, an enzyme that resides in the cytoplasm at the tip of the cilium and phosphorylates kinesin-2. It is this event that facilitates the transformation of anterograde intraciliary movement into retrograde intraciliary motion.

B. Basolateral Surface Modifications (See Graphic 2-1)

The basolateral surface is really composed of a **lateral** and a **basal domain**. Each region has its own specialized adaptation and will be described as such. The lateral domain presents its specific junctional complexes and the basal domain displays hemidesmosomes and the basal lamina.

1. Lateral Domain

Junctional complexes, which occupy only a minute region of the lateral cell surfaces, are visible with light microscopy as **terminal bars**, structures that encircle the entire cell. Terminal bars are composed of three components: **zonula**

occludens (tight or occluding junction), **zonula adherens** (adhering junction), and **macula adherens** (**desmosome**, also adhering junction). The first two are belt-like so that they encircle the cell, whereas desmosomes do not, although in some epithelial cells, such as the endothelium, the tight junctions and adhering junctions are formed as ribbon-like configurations rather than belt-like and then they are known as fascia occludens and fascia adherens, respectively. Additionally, another type of junction, the **gap junction** (communicating junction), permits two cells to communicate with each other.

Zonulae occludentes are formed in such a fashion that the plasma membranes of the two adjoining cells are very close to each other and the transmembrane proteins of the two cells contact each other in the extracellular space. There are a number of transmembrane proteins that participate in the formation of the zonula occludens, **claudins**, **occludins**, **junctional adhesion molecules**, **ZO-1**, **ZO-2**, and **ZO-3 proteins**, among others. Although all of these proteins are necessary to exclude material from traversing the paracellular route, it is the claudins that form a physical barrier that cannot be penetrated and it is important to note that claudins do not require the presence of calcium ions to remain attached to their counterparts located in the adjacent cell membrane. Additionally, it should be noted that here are some claudins that possess aqueous channels that are designed to permit the movement of ions, water, and some very small molecules. These proteins are preferentially adherent to the P-face (protoplasmic face) of the membrane and form characteristic ridges evident in freeze fracture preparation, whereas the E-face (extracellular face) presents corresponding grooves. The zonulae occludentes are also responsible for preventing integral proteins of the cell from migrating from the apical surface to the basolateral surface and vice versa.

The plasma membranes of adjacent epithelial cells are farther apart in the region of the *zonula adherens*. **Cell adhesion molecules** (CAMs) are the most significant components of adhering junctions of epithelial cells, and in the zonulae adherentes, they are calcium-dependent proteins, known as **E-cadherins**. The cytoplasmic moiety of the E-cadherins has binding sites for **catenins**, which, in turn, bind to **vinculin** and **α-actinin**, which are capable of forming bonds with the **thin filaments** of the cytoskeleton. In this fashion, in the presence of calcium in the extracellular space, the two epithelial cells adhere to each other and the adherence is reinforced by the cytoskeleton of the two cells. Moreover, the zonulae adherentes reinforce and stabilize the zonulae occludentes as well as distribute stresses across the epithelial sheet.

Maculae adherentes (**desmosomes**) resemble spot welding that holds the two cells together. As their name implies, they are not continuous structures as

are the two zonulae but are discrete entities. Desmosomes require the presence of two cells, and they are composed of an outer and inner intracellular **attachment plaque** (**dense plaques**) in each cell. The outer attachment plaques are composed of **plakoglobins** and **plakophilins** that are attached to each other by the assistance of a family of proteins known as **desmoplakins**. The outer attachment plaques adhere to the cytoplasmic aspect of the two adjacent cell membranes as mirror images of each other. Intermediate filaments enter and leave the cytoplasmic aspect of the outer dense plaque resembling curved ends of hairpins and these curved ends form the less dense inner attachment plaque. Embedded into the plaques are transmembrane, calcium-dependent cadherins, **desmogleins** and **desmocollins**. The extracellular moieties of desmogleins and desmocollins of the adjoining cells contact each other in the extracellular space and, in the presence of calcium ions, attach the two cells to each other.

In the regions of **gap junctions** (communicating junctions, **nexus**), the two cell membranes are very close to each other, about 2 nm apart. Interposed within the cell membrane of each cell and meeting each other are **connexons**, composed of six subunits known as a **connexins**; these multipass proteins form a cylindrical structure with a central pore. A connexon of one cell matches the connexon of the other cell and thus form an aqueous channel, about 2 nm in diameter, between the two cells that permits the water, ions, and molecules smaller than 1 kD in size to traverse the channel and go from one cell into the next. Each cell has the ability to open or close the channel, and this regulation is calcium as well as pH dependent. In this fashion, a healthy cell can shut off communication with a cell that may be damaged. Each gap junction may be composed of several thousand connexons crowded together.

2. Basal Surface Modifications

The basal cell membrane of the cell is affixed to the basal lamina by adhering junctions known as **type I** or **type II hemidesmosomes**. Morphologically, they resemble half of a desmosome, but their biochemical composition and clinical significance demonstrate enough dissimilarity that hemidesmosomes are no longer viewed as being merely one half of a desmosome. Type I hemidesmosomes are more intricate and are located in stratified squamous and pseudostratified epithelia, whereas type II hemidesmosomes are simpler and are located in simple cuboidal and simple columnar epithelia. Only the type I hemidesmosome will be described; it has an **intracellular plaque**, composed mostly of **plectin**, **BP230 (plakin proteins)**, and **erbin**. **Tonofilaments** (intermediate filaments) terminate in the plaque by interacting with BP230 and plectin. Hemidesmosomes also possess dense clusters of transmembrane protein

components known as **α6β4 integrin molecules**, whose cytoplasmic moiety is embedded in the plaque and is attached to it by interacting with BP230 and erbin thereby ensuring that the hemidesmosome is anchored to the cytoskeleton. The extracellular regions of the integrin molecules and of the BP180 molecules contact laminin and type IV collagen of the basal lamina and bind to them if extracellular calcium is present. In this manner, hemidesmosomes assist in the anchoring of epithelial sheets to the adjacent basal lamina.

The **basement membrane**, interposed between epithelium and connective tissue, is composed of an epithelially derived component, the **basal lamina**, and a connective tissue–derived region, the **lamina reticularis**. The basal lamina is further subdivided into two regions, the **lamina lucida** and the **lamina densa**. Although some investigators, using low-temperature, high-pressure freezing techniques of fixation, are beginning to question the existence of the lamina lucida, this *Atlas* will continue to adhere to the concept of a lamina lucida component of the basal lamina. The lamina lucida is that region of the basal lamina that houses the extracellular moieties of the transmembrane **laminin receptors**, namely, the **integrin** and **dystroglycans** molecules. The lamina lucida also houses the glycoproteins **laminin**, **entactin**, and **perlacans**. The lamina densa is composed of **type IV collagen**, coated by laminin, entactin, and perlacan on its epithelial surface, and **fibronectin** and perlacan on the lamina reticularis surface. Additionally, two other **collagen types**, **XV and XVIII**, are also present in the lamina densa. The lamina densa adheres to the **lamina reticularis**, the thickest region of the basement membrane. The lamina reticularis is composed mostly of **type III collagen**, proteoglycans, glycoproteins, as well as of **anchoring fibers** (**type VII collagen**) and **microfibrils** (**fibrillin**). Type I and type III collagen fibers enter the lamina reticularis from its interface with the connective tissue to affix the two structures to each other. In this fashion, the epithelium and the connective tissue form firm bonds with each other. The basement membrane (and in certain areas where the lamina reticularis is absent and only the basal lamina is present) functions as structural supports for the epithelium, as molecular filters (e.g., in the renal glomerulus), in regulating the migration of certain cells across epithelial sheaths (e.g., preventing entry to fibroblasts but permitting access to lymphoid cells), in epithelial regeneration (e.g., in wound healing, where it forms a surface along which regenerating epithelial cells migrate), and in cell-to-cell interactions (e.g., formation of myoneural junctions).

C. Epithelial Cell Renewal

Epithelial cells usually undergo regular turnover because of their function and location. For example, cells of the epidermis that are sloughed from the surface originated approximately 28 days earlier by mitosis from cells of the basal layers. Other cells, such as those lining the small intestine, are replaced every few days. Still others continue to proliferate until adulthood is reached, at which time the mechanism is shut down. However, when large numbers of cells are lost, for example, because of injury, certain mechanisms trigger the proliferation of new cells to restore the cell population.

CLINICAL CONSIDERATIONS

Bullous Pemphigoid

Bullous pemphigoid, a rare autoimmune disease, is caused by autoantibodies binding to some of the protein components of hemidesmosomes. Individuals afflicted with this disease exhibit skin blistering of the groin and axilla about the flexure areas and often in the oral cavity. Fortunately, it can be controlled by steroids and immunosuppressive drugs.

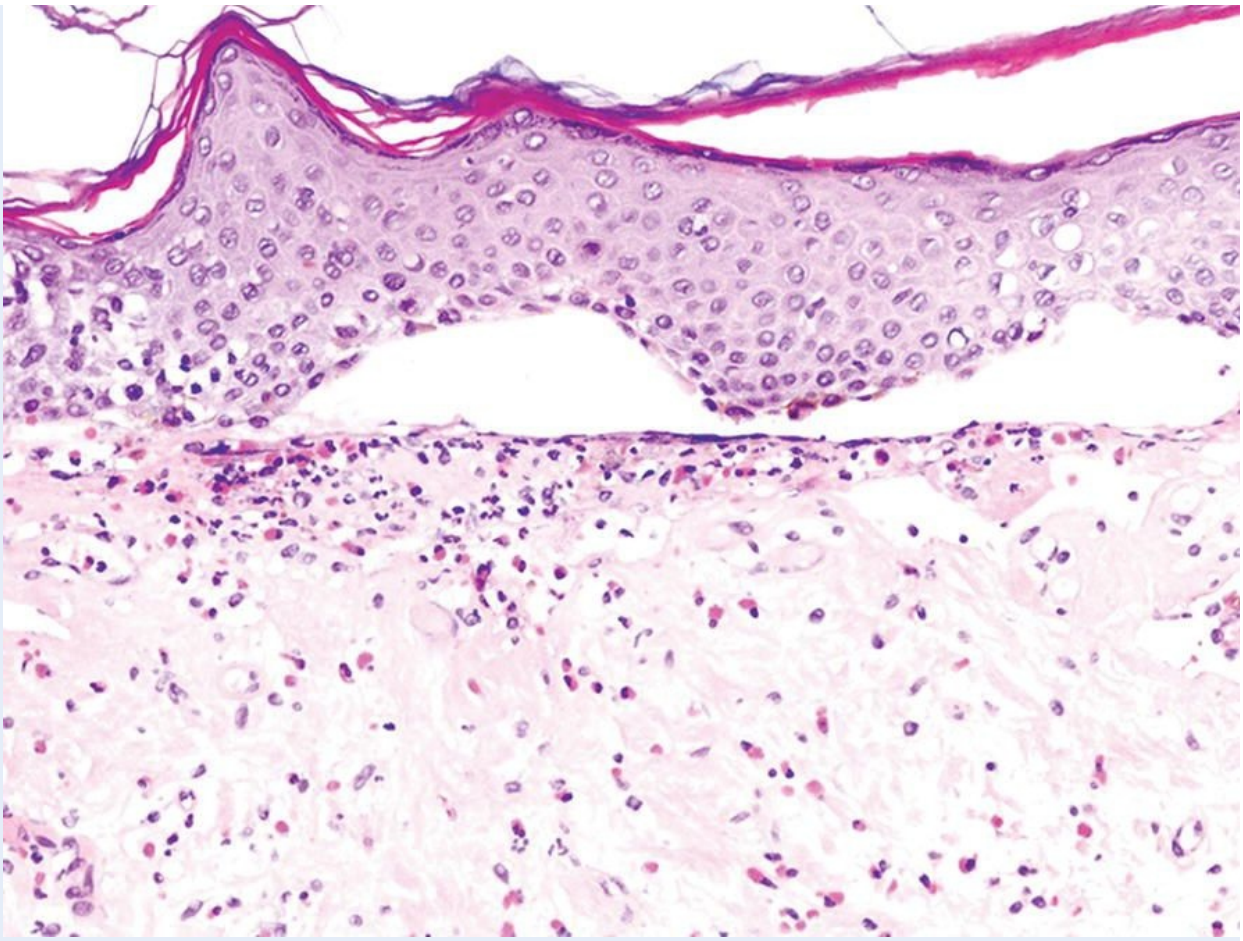

Bullous pemphigoid. Note that the epidermis is lifted from the dermis, a characteristic of bullous pemphigoid because the hemidesmosomes are attacked by the immune system thus separating the epidermis from the underlying dermis, which displays the presence of an inflammatory infiltrate of neutrophils, lymphocytes, and eosinophils. (Reprinted from Mills SE, et al., eds. Sternberg's Diagnostic Surgical Pathology, 6th ed. 2015. p. 18, with permission.)

Pemphigus Vulgaris

Pemphigus vulgaris is an autoimmune disease, caused by autoantibodies binding to some of the components of desmosomes. This disease causes blistering and is usually found occurring in middle-aged individuals. It is a relatively dangerous disease since the blistering can easily lead to infections. Frequently, this disease also responds to steroid therapy.

Tumor Formation

Under certain pathologic conditions, mechanisms that regulate cell

proliferation do not function properly; thus, epithelial proliferation gives rise to tumors that may be benign if they are localized or malignant if they wander from their original site and metastasize (seed) to another area of the body and continue to proliferate. Malignant tumors that arise from surface epithelium are termed carcinomas, whereas those developing from glandular epithelium are called adenocarcinomas.

Metaplasia

Epithelial cells are derived from certain germ cell layers, possess a definite morphology and location, and perform specific functions; however, under certain pathological conditions, they may undergo metaplasia, transforming into another epithelial cell type. An example of such metaplasia occurs in the lining epithelium of the oral cavity of individuals who smoke or use chewing tobacco as well as in Barrett's esophagus, where the long-term gastric reflux causes the epithelium of the lower portion of the esophagus to resemble the cardiac stomach but with the presence of goblet cells rather than surface-lining cells.

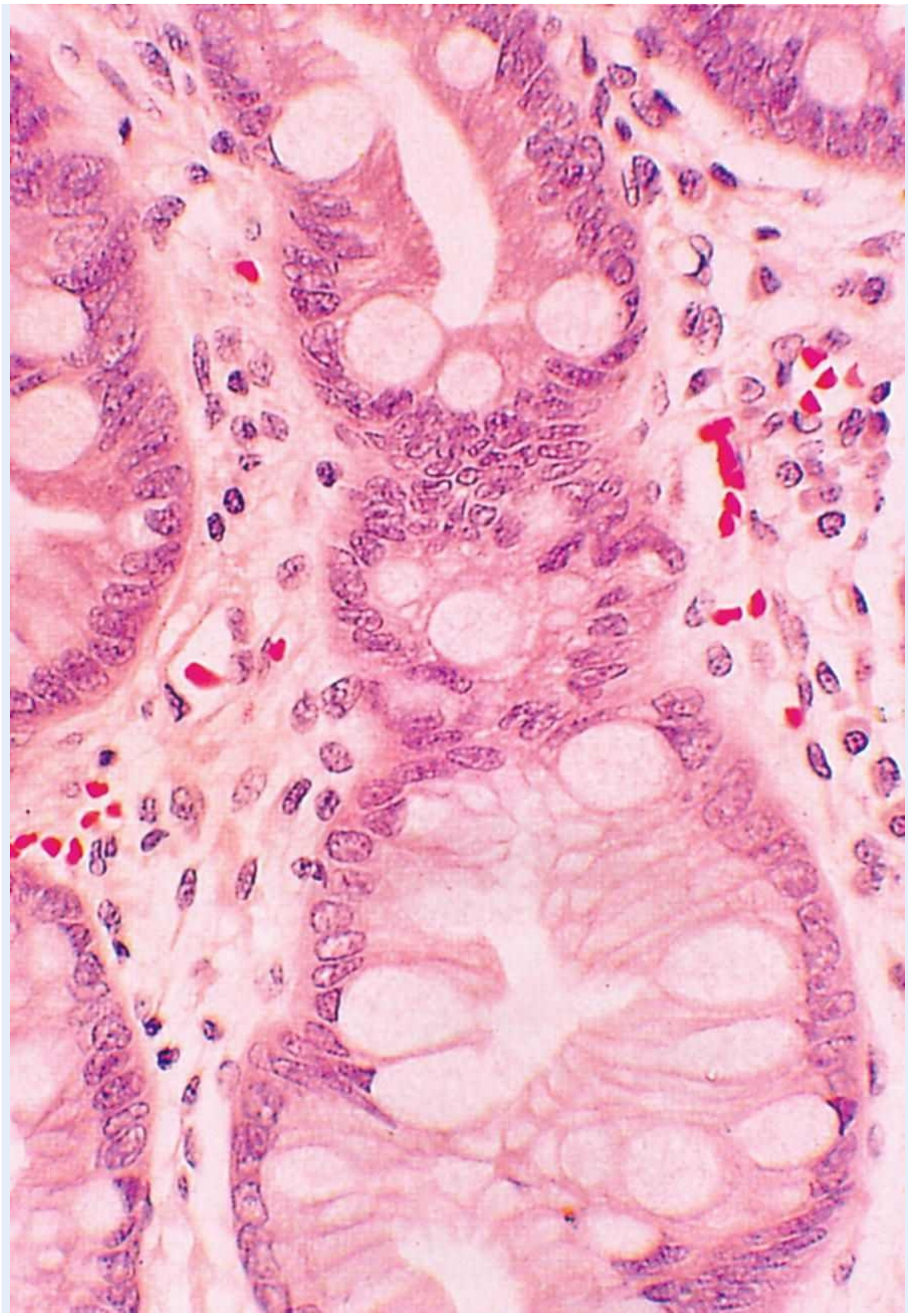

Metaplasia in a case of Barrett's esophagus. Note that the normal esophageal epithelium, stratified squamous nonkeratinized, has been replaced by a simple columnar epithelium resembling that of the cardiac stomach but rich in goblet cells. (Reprinted from Mills SE. Histology for Pathologists, 4th ed. Philadelphia: Lippincott Williams & Wilkins, 2012. p. 623, with permission.)

Cholera

Cholera toxins cause the release of tremendous volumes of fluid from the individual afflicted by that disease. The toxin attacks the zonulae occludentes by disturbing the proteins ZO-1 and ZO-2, thereby disrupting the zonula occludentes and permitting the paracellular movement of water and electrolytes. The patient has uncontrolled diarrhea and subsequent fluid and electrolyte loss. If the fluids and salts are not replaced in a timely manner, the patient dies.

Psoriasis Vulgaris

Psoriasis affects approximately 2% of the population and may have a familial trait. It usually begins its course between 10 and 40 years of age, and it first appears as patches of dry skin that is raised and is reddish in color on the knees, scalp, elbows, back, or the buttocks. It is believed to be an immune disorder that causes a higher than normal mitotic activity of the cells of the stratified squamous keratinized epithelium, the epidermis, of the skin. In most individuals, this condition has no symptoms other than the unsightly appearance of the skin. In some individuals, however, the condition is accompanied by pain and/or itching or both.

The normal keratinized stratified squamous epithelium of skin of this patient is greatly modified. Note that the stratum spinosum layer is greatly thickened and the cells of the stratum corneum appear to possess nuclei. Higher magnification of that area, however (not shown), demonstrates that the nuclei belong to neutrophils that invaded the epithelium. Also, note the absence of the stratum granulosum and lucidum, which confirms that this specimen is not taken from regions of thick skin, namely, the palm of the hand or the sole of the foot. The large number of nuclei present in the papillary layer of the dermis belongs to lymphocytic infiltrate. (Reprinted from Mills SE, et al., eds. Sternberg's Diagnostic Surgical Pathology, 6th ed. Philadelphia: Lippincott Williams & Wilkins, 2015. p. 7, with permission.)

GRAPHIC 2-1 Junctional Complex

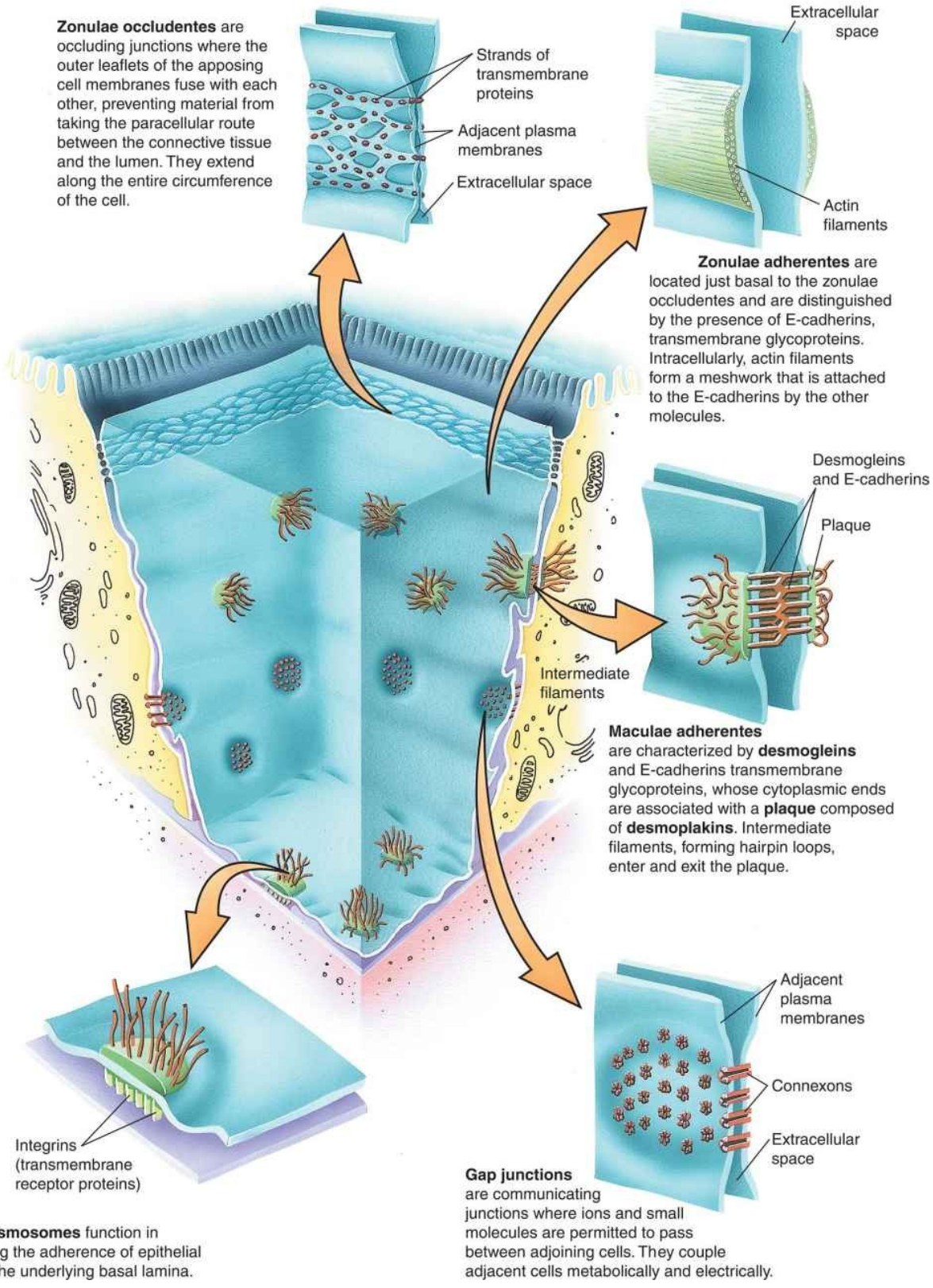
Zonulae occludentes are occluding junctions where the outer leaflets of the apposing cell membranes fuse with each other, preventing material from taking the paracellular route between the connective tissue and the lumen. They extend along the entire circumference of the cell.
Strands of transmembrane proteins
Adjacent plasma membranes
Extracellular space
Extracellular space
Actin filaments
Zonulae adherentes are located just basal to the zonulae occludentes and are distinguished by the presence of E-cadherins, transmembrane glycoproteins. Intracellularly, actin filaments form a meshwork that is attached to the E-cadherins by the other molecules.
Desmogleins and E-cadherins
Plaque
Intermediate filaments
Maculae adherentes are characterized by desmogleins and E-cadherins transmembrane glycoproteins, whose cytoplasmic ends are associated with a plaque composed of desmoplakins. Intermediate filaments, forming hairpin loops, enter and exit the plaque.
Adjacent plasma membranes
Connexons
Extracellular space
Gap junctions are communicating junctions where ions and small molecules are permitted to pass between adjoining cells. They couple adjacent cells metabolically and electrically.
Integrins (transmembrane receptor proteins)
Hemidesmosomes function in mediating the adherence of epithelial cells to the underlying basal lamina.

GRAPHIC 2-2 Salivary Gland

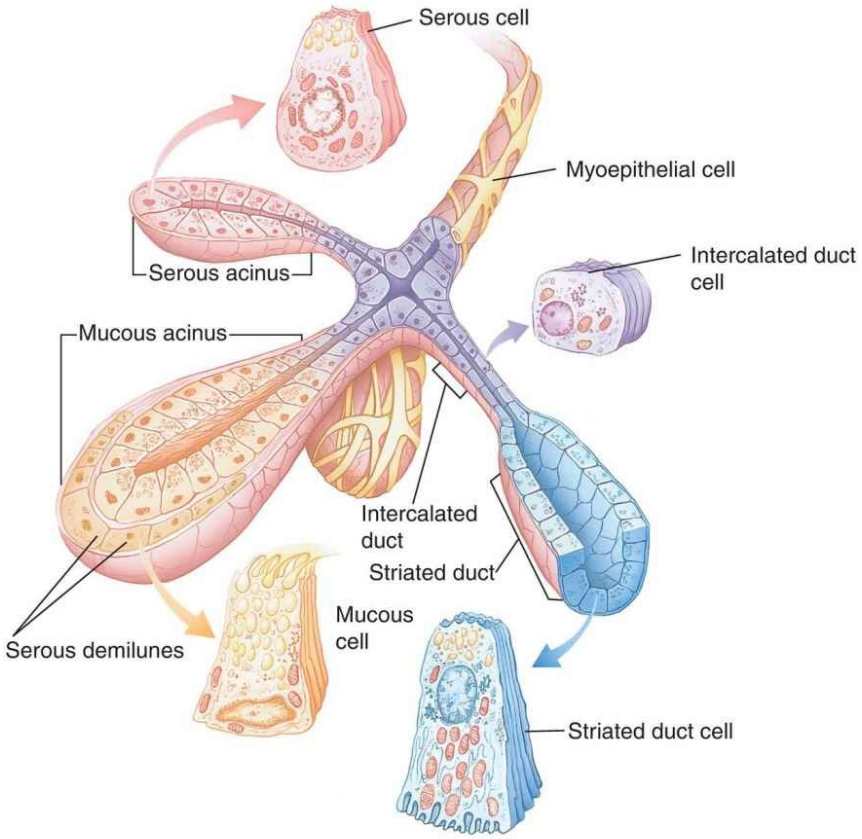
Serous cell
Myoepithelial cell
Intercalated duct cell
Serous acinus
Mucous acinus
Intercalated duct
Striated duct
Mucous cell
Serous demilunes
Striated duct cell

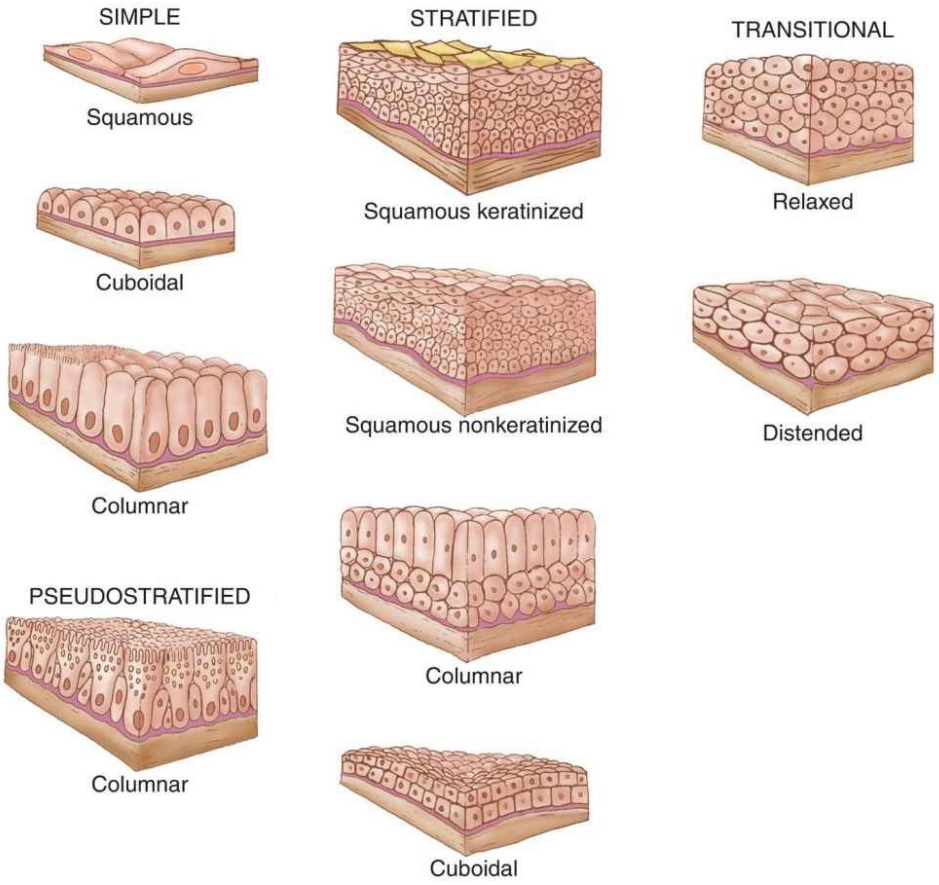
SIMPLE
Squamous
Cuboidal
Columnar
PSEUDOSTRATIFIED
Columnar
STRATIFIED
Squamous keratinized
Squamous nonkeratinized
Columnar
Cuboidal
TRANSITIONAL
Relaxed
Distended

PLATE 2-1 Simple Epithelia and Pseudostratified Epithelium

FIGURE 1 Simple squamous epithelium. Kidney. Monkey. Plastic section. ×540.

The lining of the **lumen** (L) of this small arteriole is composed of a simple **squamous epithelium** (SE) (known as the endothelium). The cytoplasm of these cells is highly attenuated and can only be approximated in this photomicrograph as a thin line (between the *arrowheads*). The boundaries of two contiguous epithelial cells cannot be determined with the light microscope. The **nuclei** (N) of the squamous epithelial cells bulge into the lumen, characteristic of this type of epithelium. Note that some of the nuclei appear more flattened than do others. This is due to the degree of agonal contraction of the **smooth muscle** (M) cells of the vessel wall.

FIGURE 2 Simple squamous and simple cuboidal epithelia. x.s. Kidney. Paraffin section. ×270.

The medulla of the kidney provides ideal representation of simple squamous and simple cuboidal epithelia. Simple squamous epithelium, as in the previous figure, is easily recognizable due to flattened but somewhat bulging **nuclei** (N). Note that the cytoplasm of these cells appears as thin, dark lines (between *arrowheads*); however, it must be stressed that the dark lines are composed of not only attenuated cells but also the surrounding basement membranes. The **simple cuboidal epithelium** (CE) is very obvious. The lateral cell membranes (*arrow*) are clearly evident in some areas; even when they cannot be seen, the relationships of the round nuclei permit an imaginary approximation of the extent of each cell. Note that simple cuboidal cells, in section, appear more or less like small squares with centrally positioned nuclei.

FIGURE 3 Simple columnar epithelium. Monkey. Plastic section. ×540.

The simple columnar epithelium of the duodenum in this photomicrograph displays a very extensive **brush border** (MV) on the apical aspect of the cells. The **terminal web** (TW), where microvilli are anchored, appears as a dense line between the brush border and the apical cytoplasm. Distinct dots (*arrowheads*) are evident, which, although they appear to be part of the terminal web, are actually terminal bars, resolved by the electron microscope to be junctional complexes between contiguous cells. Note that the cells are tall and slender, and their **nuclei** (N), more or less oval in shape, are arranged rather uniformly at the same level in each cell. The basal aspects of these cells lie on a basement membrane (*arrows*), separating the epithelium from the **connective tissue** (CT). The **round nuclei** (rN) noted within the epithelium actually belong to leukocytes migrating into the **lumen** (L) of the duodenum. A few **goblet cells** (GC) are also evident.

FIGURE 4 Pseudostratified columnar epithelium with cilia. Paraffin section. ×270.

The first impression conveyed by this epithelium from the nasal cavity is that it is stratified, being composed of at least four layers of cells; however, careful observation of the *inset* (×540) demonstrates that these are closely packed cells of varying heights and girth, each of which is in contact with the basement membrane. Here, unlike in the previous photomicrograph, the **nuclei** (N) are not uniformly arranged, and they occupy about three-fourths of the epithelial layer. The location and morphology of the nuclei provide an indication of the cell type. The short **basal cells** (BC) display small, round to oval nuclei near the basement membrane. The tall, ciliated cells (*arrows*) possess large, oval nuclei. The **terminal web** (TW) supports tall, slender cilia (C), which propel mucus along the epithelial surface. The connective tissue is highly vascularized and presents good examples of simple squamous epithelia (*arrowheads*) that compose the endothelial lining of **blood** (BV) and **lymph vessels** (LV).

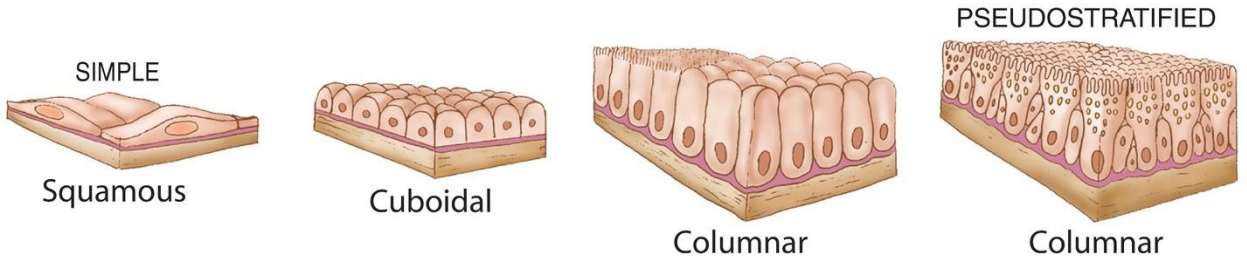

KEY

BC	basal cell	**GC**	goblet cell	**rN**	round nucleus
BV	blood vessel	**L**	lumen	**SE**	simple squamous epithelium
C	cilia	**LV**	lymph vessel	**TW**	terminal web
CE	simple cuboidal epithelium	**M**	smooth muscle		
CT	connective tissue	**MV**	brush border		
		N	nucleus		

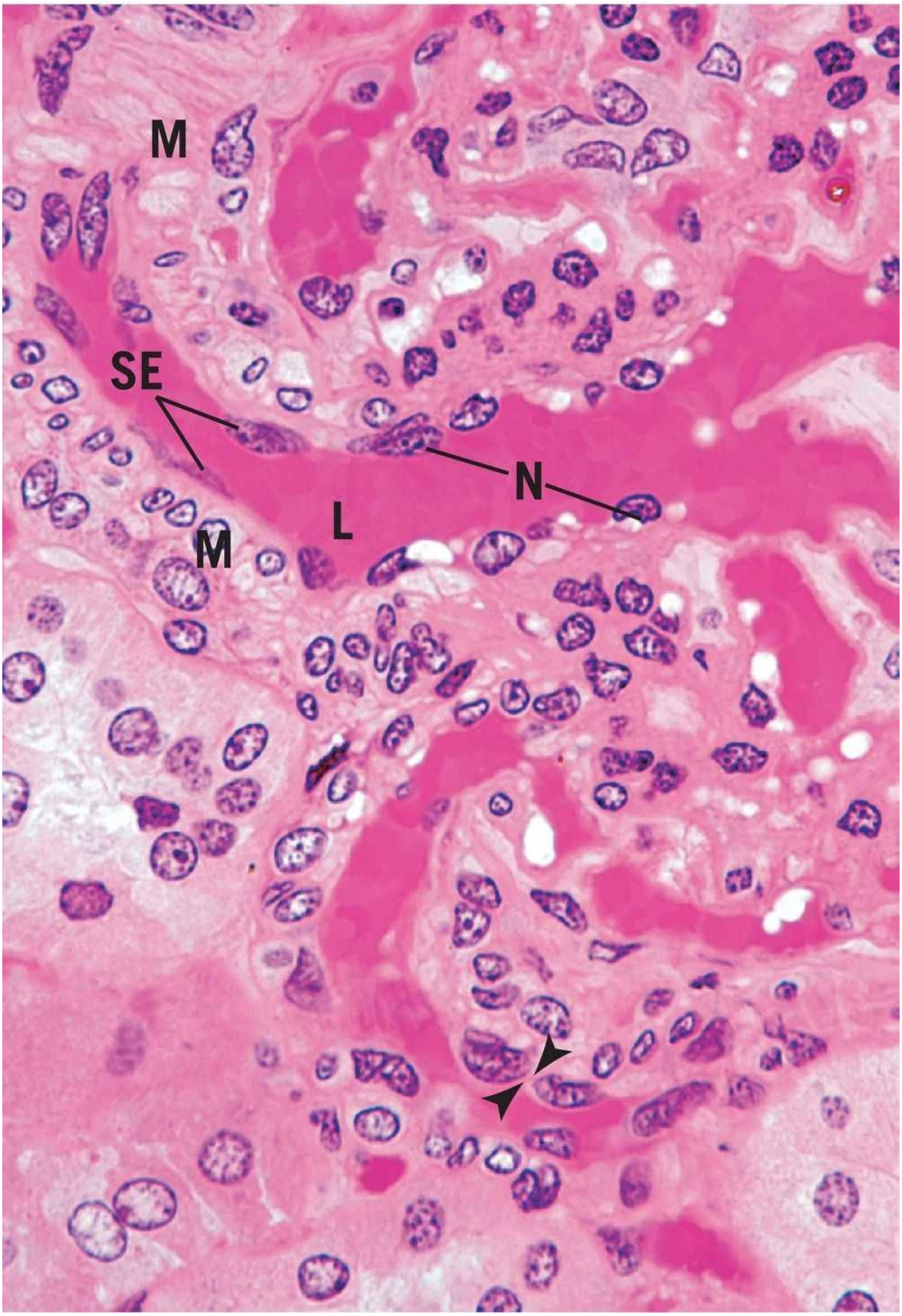
M
SE
N
L
M

FIGURE 1

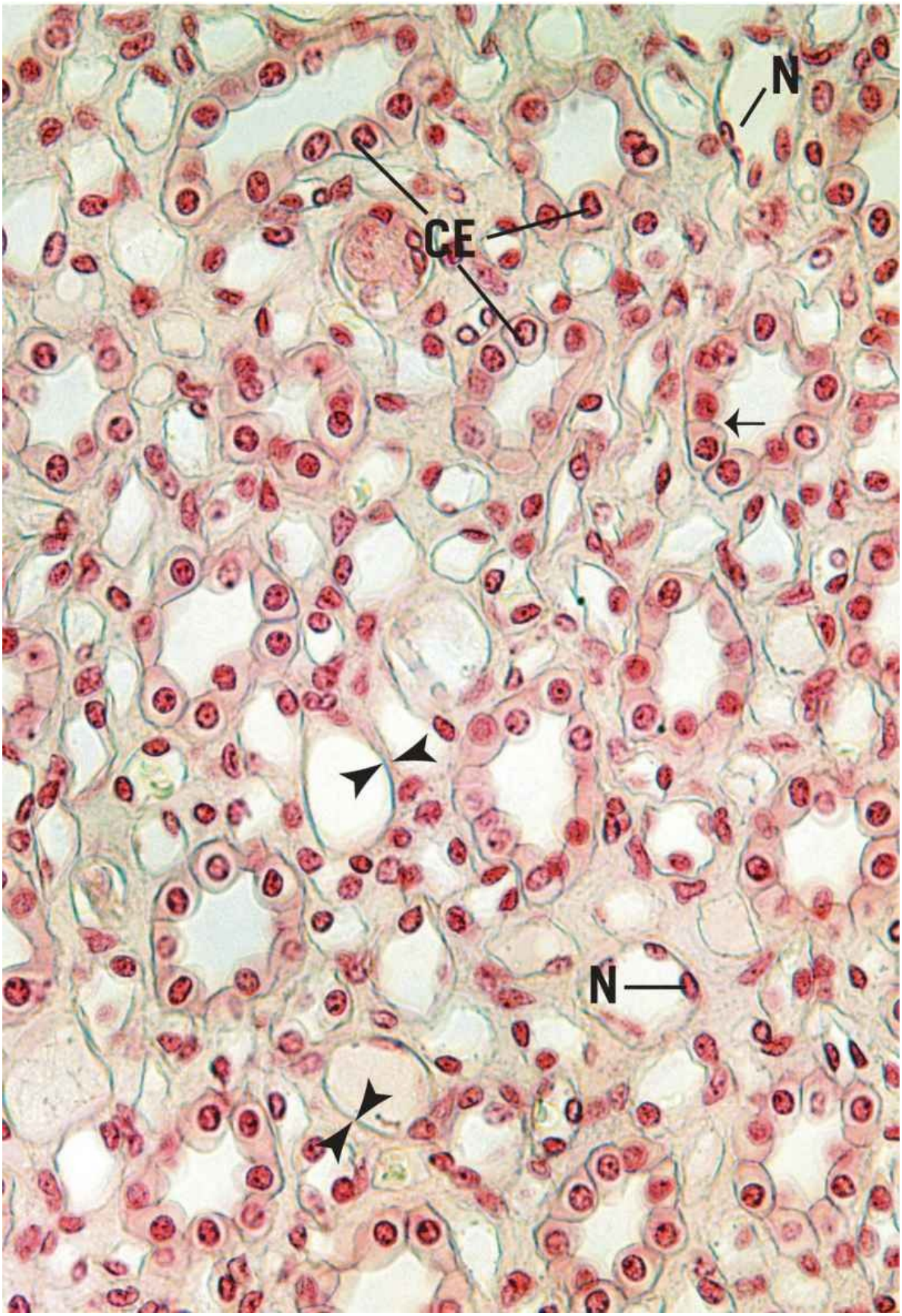
N
CE
N

FIGURE 2

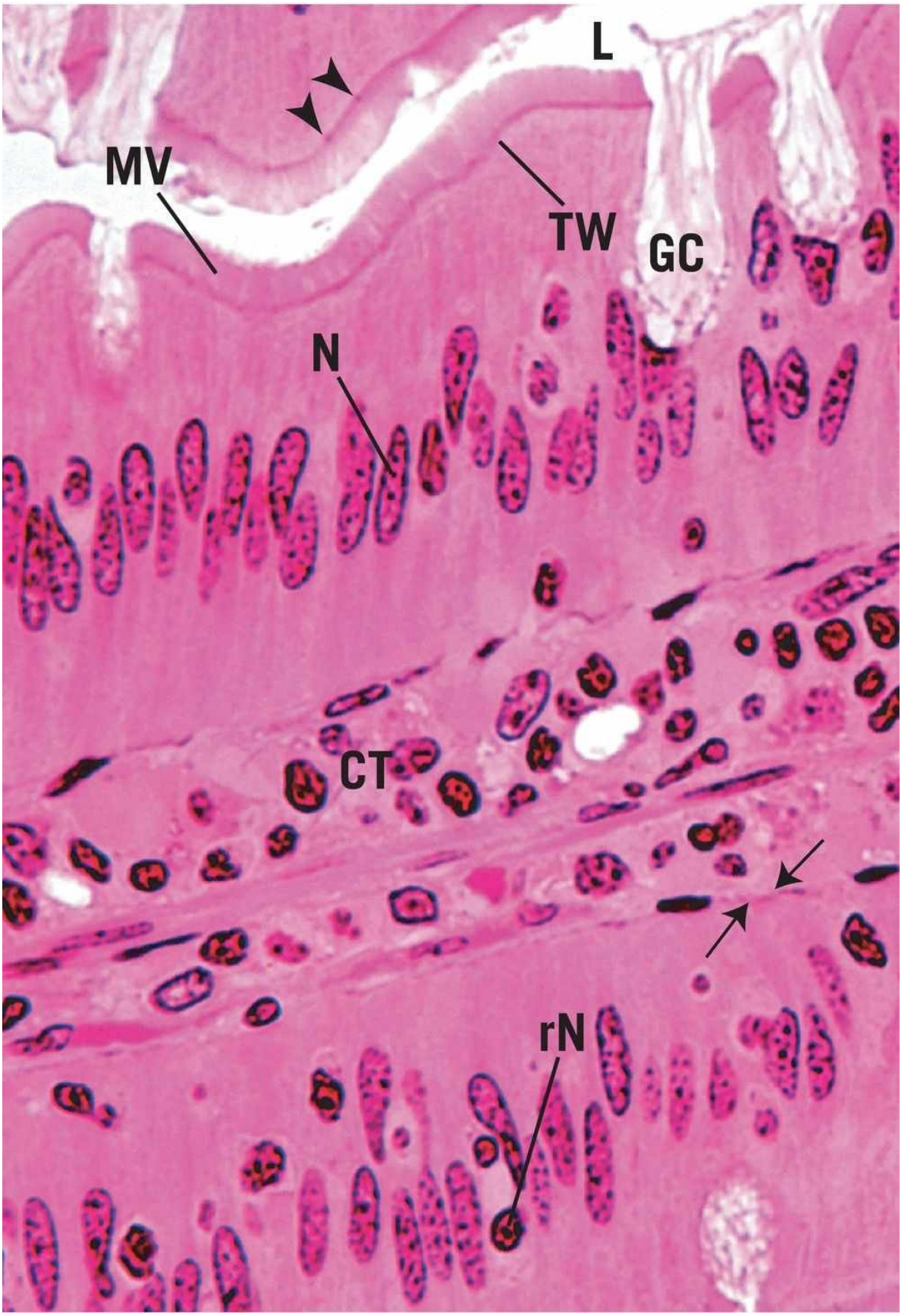
L
MV
TW
GC
N
CT
rN

FIGURE 3

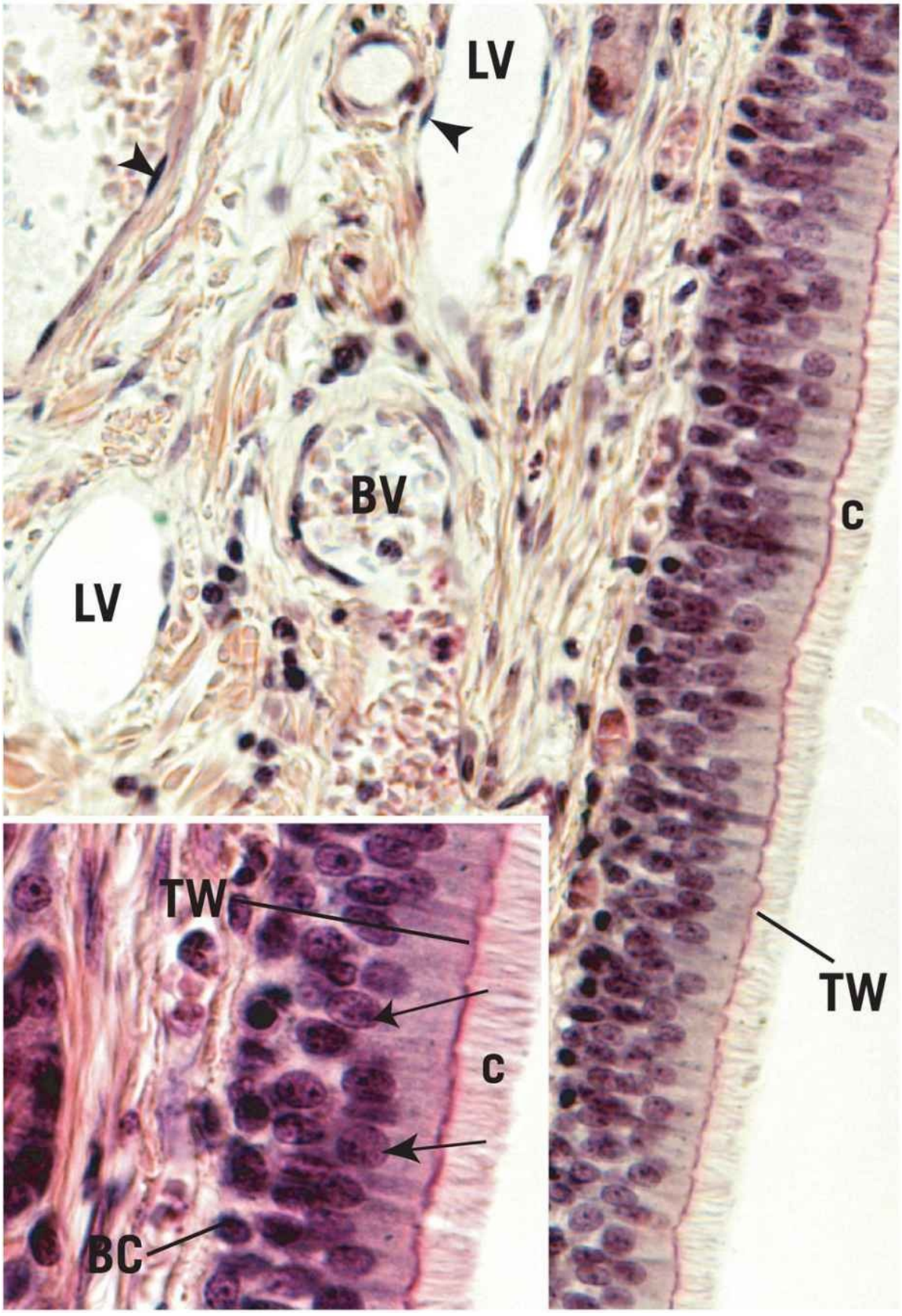
LV
LV
BV
LV
C
TW
TW
C
BC

FIGURE 4

PLATE 2-2 Stratified Epithelia and Transitional Epithelium

FIGURE 1 Stratified cuboidal epithelium. Monkey. Plastic section. ×540.

Stratified cuboidal epithelium is characterized by two or more layers of cuboid-shaped cells, as illustrated in this photomicrograph of a sweat gland duct. The **lumen** (L) of the duct is surrounded by cells whose cell boundaries are not readily evident, but the layering of the **nuclei** (N) demonstrates that this epithelium is truly stratified. The epithelium of the duct is surrounded by a **basement membrane** (BM). The other thick tubular profiles are tangential sections of the **secretory** (s) portions of the sweat gland, composed of simple cuboidal epithelium. Note the presence of a **capillary** (Cp), containing a single red blood cell, and the bulging nucleus (*arrow*) of the epithelial cell constituting the endothelial lining. The large empty space in the lower right-hand corner of this photomicrograph represents the lumen of a **lymph vessel** (LV) whose endothelial lining presents a flattened nucleus bulging into the lumen. Note that more cytoplasm is evident near the pole of the nucleus (*arrowhead*) than elsewhere.

FIGURE 2 Stratified squamous nonkeratinized epithelium. Plastic section. ×270.

The lining of the esophagus provides a good example of stratified squamous nonkeratinized epithelium. The lack of vascularity of the epithelium, which is approximately 30 to 35 cell layers thick, is clearly evident. Nourishment must reach the more superficial cells via diffusion from blood vessels of the **connective tissue** (CT). Note that the deepest cells, which lie on the basement membrane and are known as the **basal layer** (BL), are actually cuboidal in shape. Due to their mitotic activity, they give rise to the cells of the epithelium, which, as they migrate toward the surface, become increasingly flattened. By the time they reach the surface, to be sloughed off into the **esophageal lumen** (EL),

they are squamous in morphology. The endothelial lining of a vessel is shown as scattered **nuclei** (N) bulging into the **lumen** (L), providing an obvious contrast between stratified and simple squamous epithelia.

FIGURE 3 Stratified squamous keratinized epithelium. Skin. Paraffin section. ×132.

The palm of the hand is covered by a thick stratified squamous keratinized epithelium. The definite difference between this and the preceding photomicrograph is the thick layer of nonliving cells containing **keratin** (K), which functions in protecting the deeper living cells and tissues from abrasion, desiccation, and invasion by bacterial flora. Although the various layers of this epithelium will be examined in greater detail in Chapter 11, certain features need to be examined here. Note that the interdigitation between the connective tissue **dermal ridges** (P) and the **epithelial ridges** (R) provides a larger surface area for adhesion and providing nutrients than would be offered by a merely flat interface. The **basement membrane** (BM) is a definite interval between the epithelium and the connective tissue. The basal layer of this epithelium, composed of cuboidal cells, is known as the stratum germinativum, which possesses a high mitotic activity. Cells originating here press toward the surface and, while on their way, change their morphology, manufacture proteins, and acquire different names. Note the **duct** (D) of a sweat gland piercing the base of an epidermal ridge as it continues toward the outside (*arrows*).

FIGURE 4 Transitional epithelium. Bladder. Monkey. Plastic section. ×132.

The urinary bladder, as most of the excretory portion of the urinary tract, is lined by a specialized type of stratified epithelium—the transitional epithelium. This particular specimen was taken from an empty, relaxed bladder, as indicated by the large, **round**, dome-**shaped** (rC) **cells**, some of which are occasionally binucleated (*arrow*), abutting the **lumen** (L). The epithelial cells lying on the **basement membrane** (BM) are quite small but increase in size as they migrate superficially and begin to acquire a pear shape. When the bladder is distended, the thickness of the epithelium decreases and the cells become flattened, more squamous-like. The connective tissue-epithelium interface is flat, with very little

interdigitation between them. The **connective tissue** (CT) is very vascular immediately deep to the epithelium, as is evident from the sections of the **arterioles** (A) and **venules** (V) in this field. Observe the simple squamous endothelial linings of these vessels, characterized by their bulging nuclei (*arrowheads*).

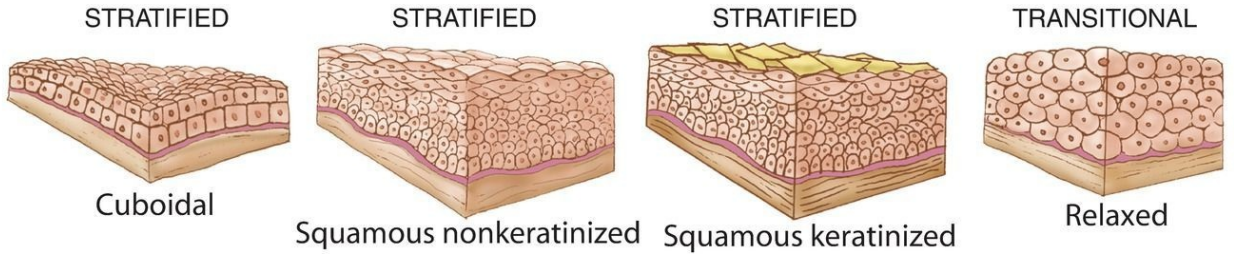

KEY

A	arteriole	**EL**	esophageal lumen	**R**	epithelial ridge
BL	basal layer	**K**	keratin	**rC**	round-shaped cell
BM	basement membrane	**L**	lumen	**s**	secretory portion
Cp	capillary	**LV**	lymph vessel	**V**	venule
CT	connective tissue	**N**	nucleus		
D	duct	**P**	dermal ridge		

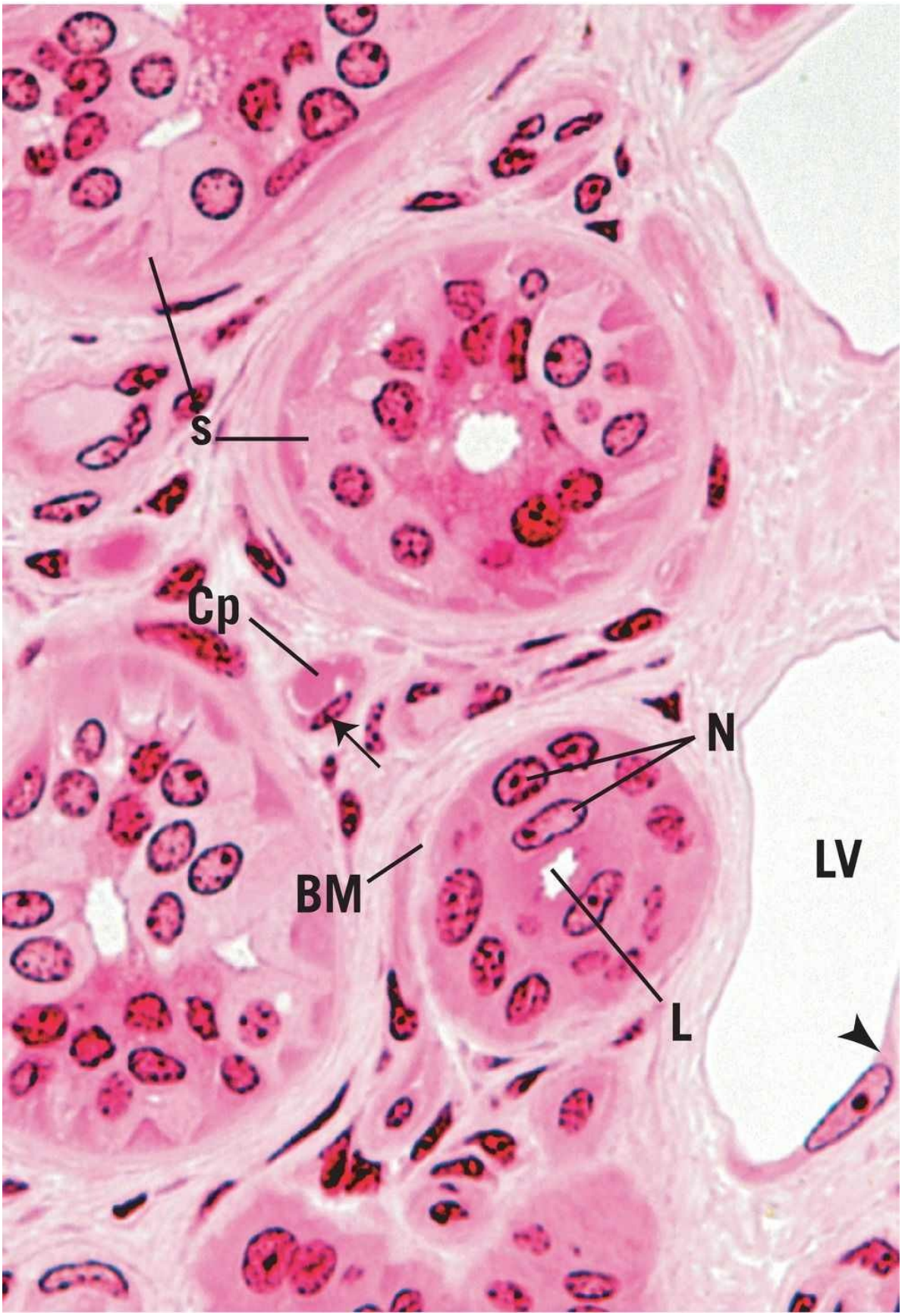
S
Cp
N
BM
LV
L

FIGURE 1

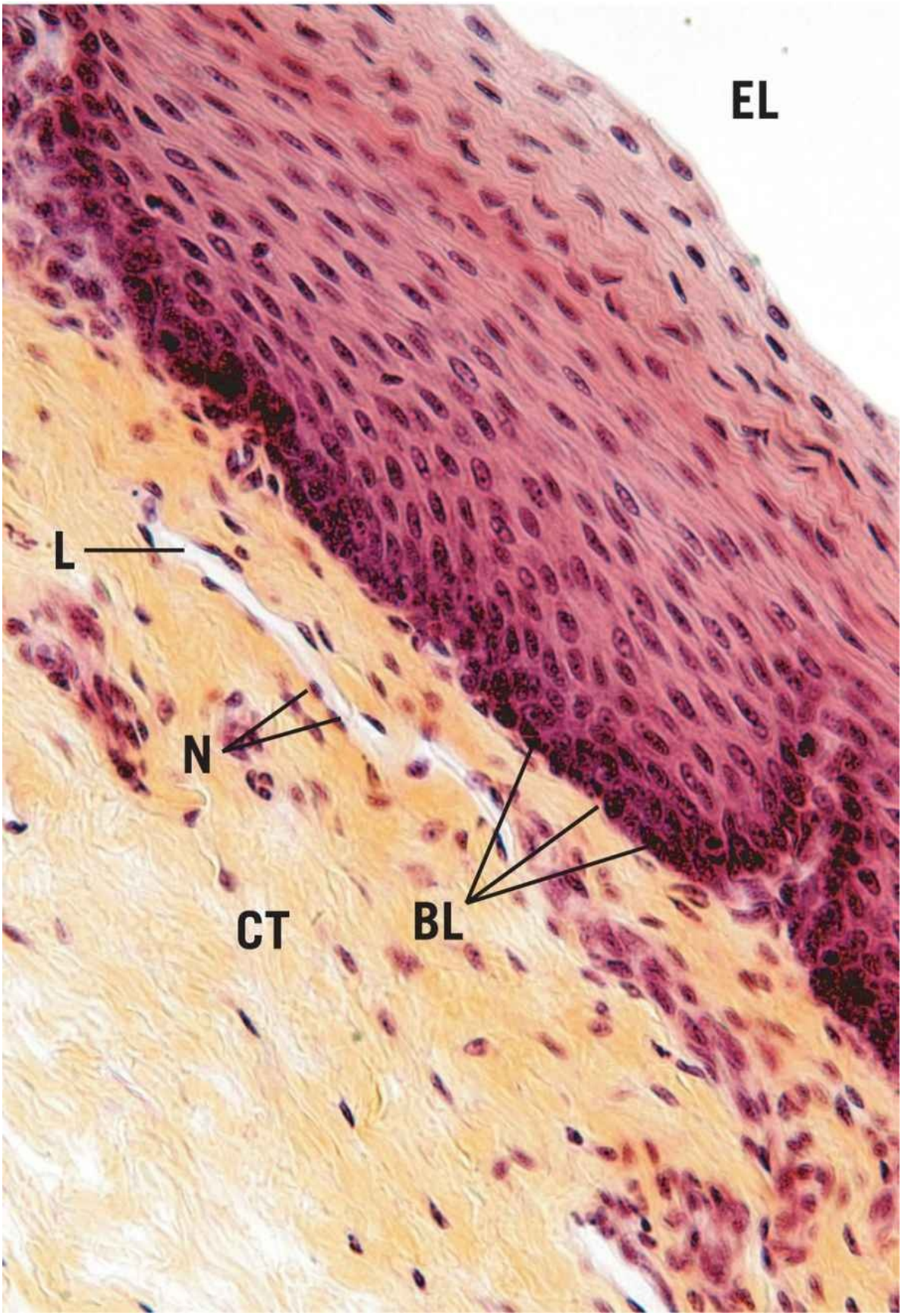
EL
L
N
CT
BL

FIGURE 2

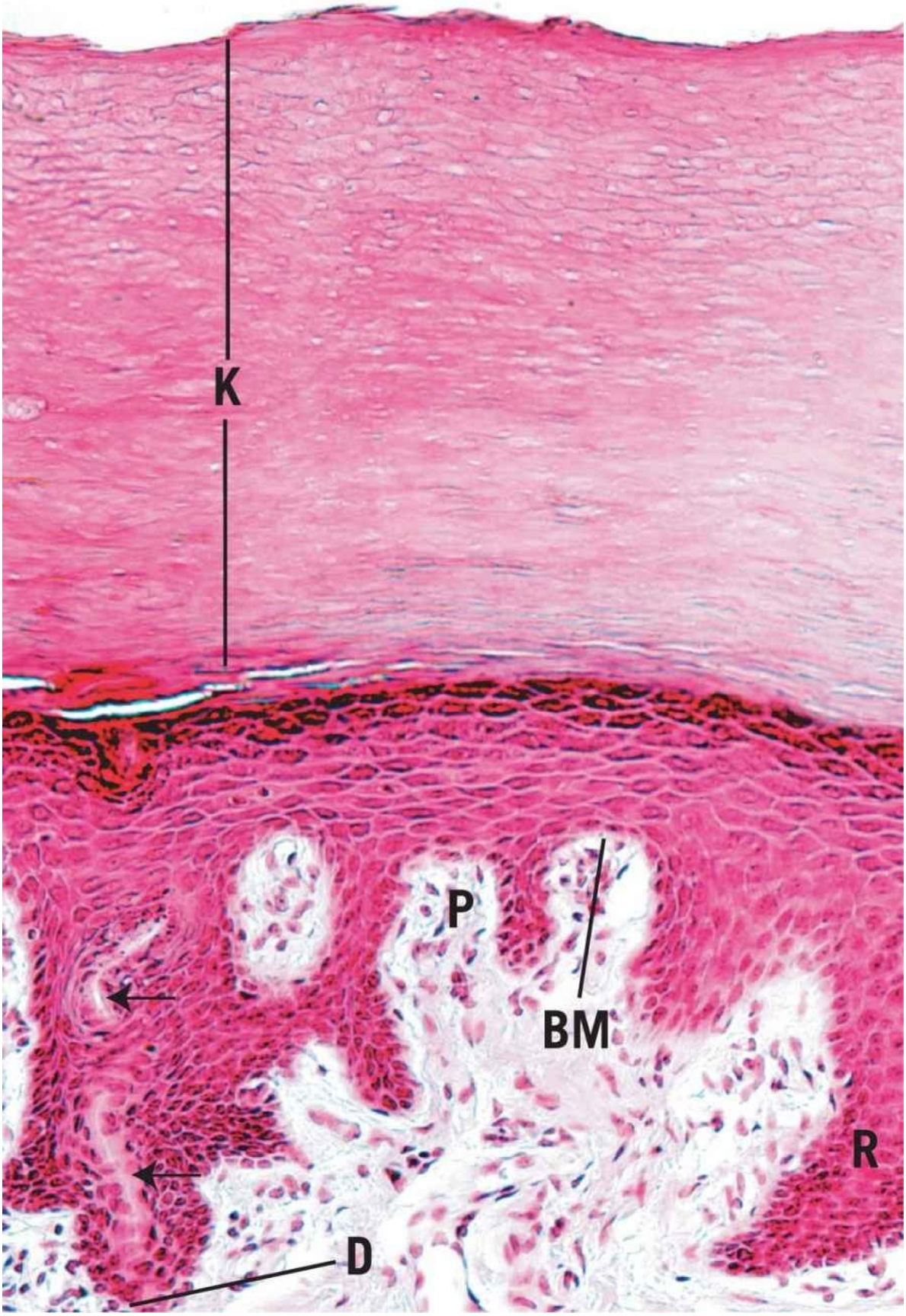
K
P
BM
R
D

FIGURE 3

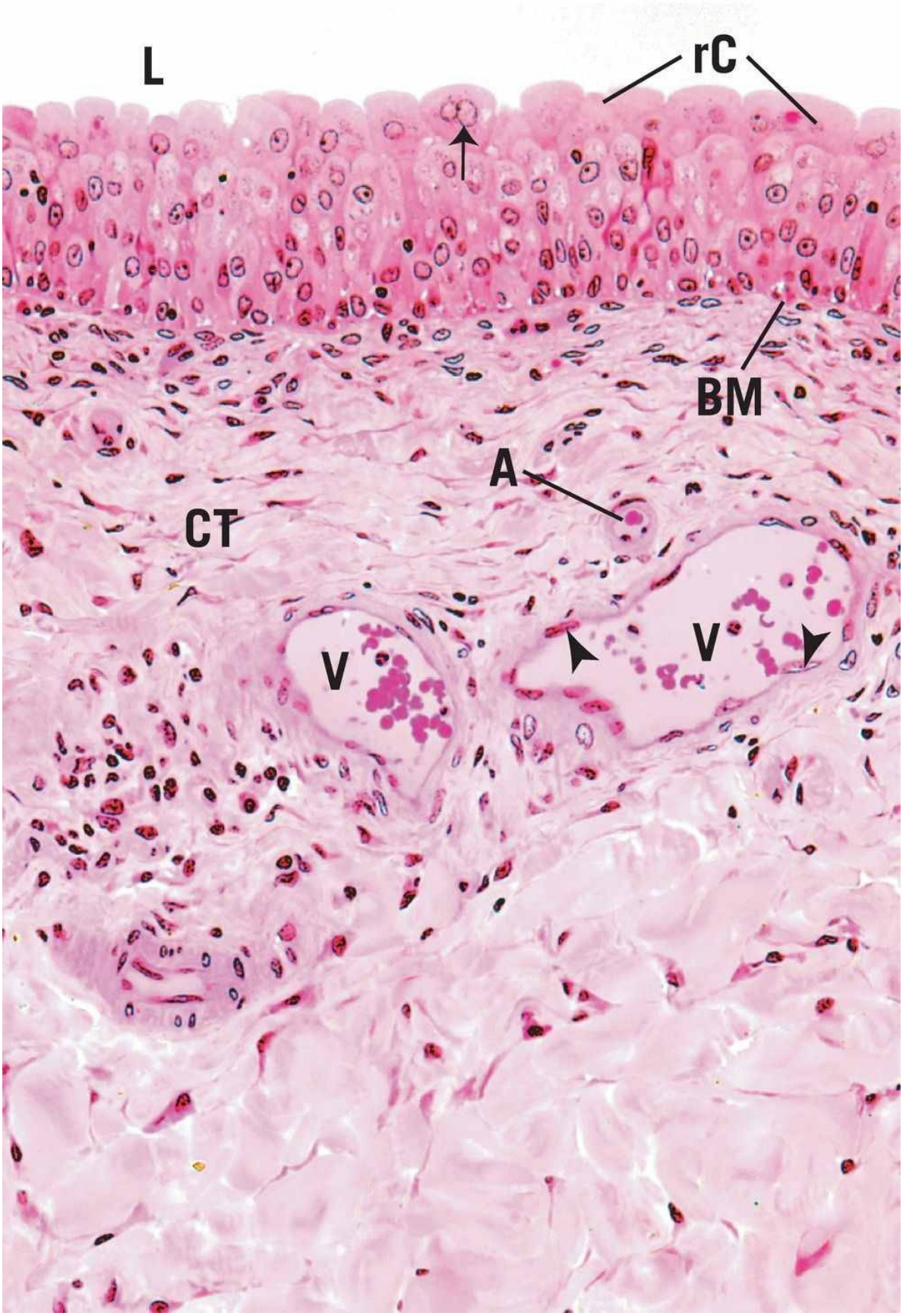
L
rC
BM
A
CT
V
V

FIGURE 4

PLATE 2-3 Pseudostratified Ciliated Columnar Epithelium, Electron Microscopy

FIGURE 1 Pseudostratified ciliated columnar epithelium. Hamster trachea. Electron microscopy. ×6,480.

The pseudostratified ciliated columnar epithelium of the trachea is composed of several types of cells, some of which are presented here. Since this is an oblique section through the epithelium, it is not readily evident here that all of these cells touch the **basal lamina** (BL). Note that the pale-staining **ciliated cells** (CC) display **rough endoplasmic reticulum** (rER), **mitochondria** (M), **Golgi apparatus** (G), and numerous cilia (C) interspersed with **microvilli** (MV). Each cilium, some of which are seen in cross-section, displays its plasma membrane and its **axoneme** (A). The cilia are anchored in the terminal web via their **basal bodies** (BB). The mitochondria appear to be concentrated in this area of the cell. The second cell types to be noted are the **mucous cells** (MC), also known as goblet cells. These cells produce a thick, viscous secretion, which appears as **secretory granules** (SG) within the apical cytoplasm. The protein moiety of the secretion is synthesized on the **rough endoplasmic reticulum** (rER), whereas most of the carbohydrate groups are added to the protein in the **Golgi apparatus** (G). The mucous cells are nonciliated but do present short, stubby **microvilli** (MV) on their apical surface. When these cells release their secretory product, they change their morphology. They no longer contain secretory granules, and their microvilli become elongated and are known as brush cells. They may be recognized by the filamentous structures within the supranuclear cytoplasm. The lower right-hand corner of this electron micrograph presents a portion of a **capillary** (Ca) containing a **red blood cell** (RBC). Observe that the highly attenuated **endothelial cell** (EC) is outside of but very close to the **basal lamina** (BL) of the tracheal epithelium. (Courtesy of Dr. E. McDowell.)

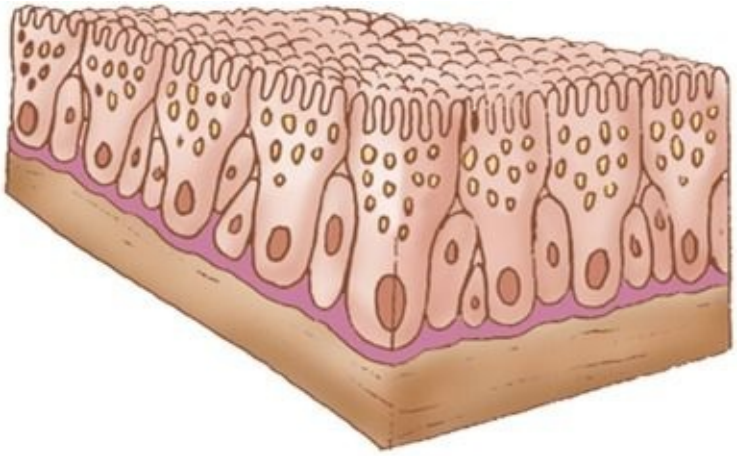

Pseudostratified columnar epithelium

KEY					
A	axoneme	**EC**	endothelial cell	**rER**	rough endoplasmic reticulum
BB	basal body	**G**	Golgi apparatus	**SG**	secretory granule
BL	basal lamina	**M**	mitochondrion		
C	cilium	**MC**	mucous cell		
Ca	capillary	**MV**	microvillus		
CC	ciliated cell	**RBC**	red blood cell		

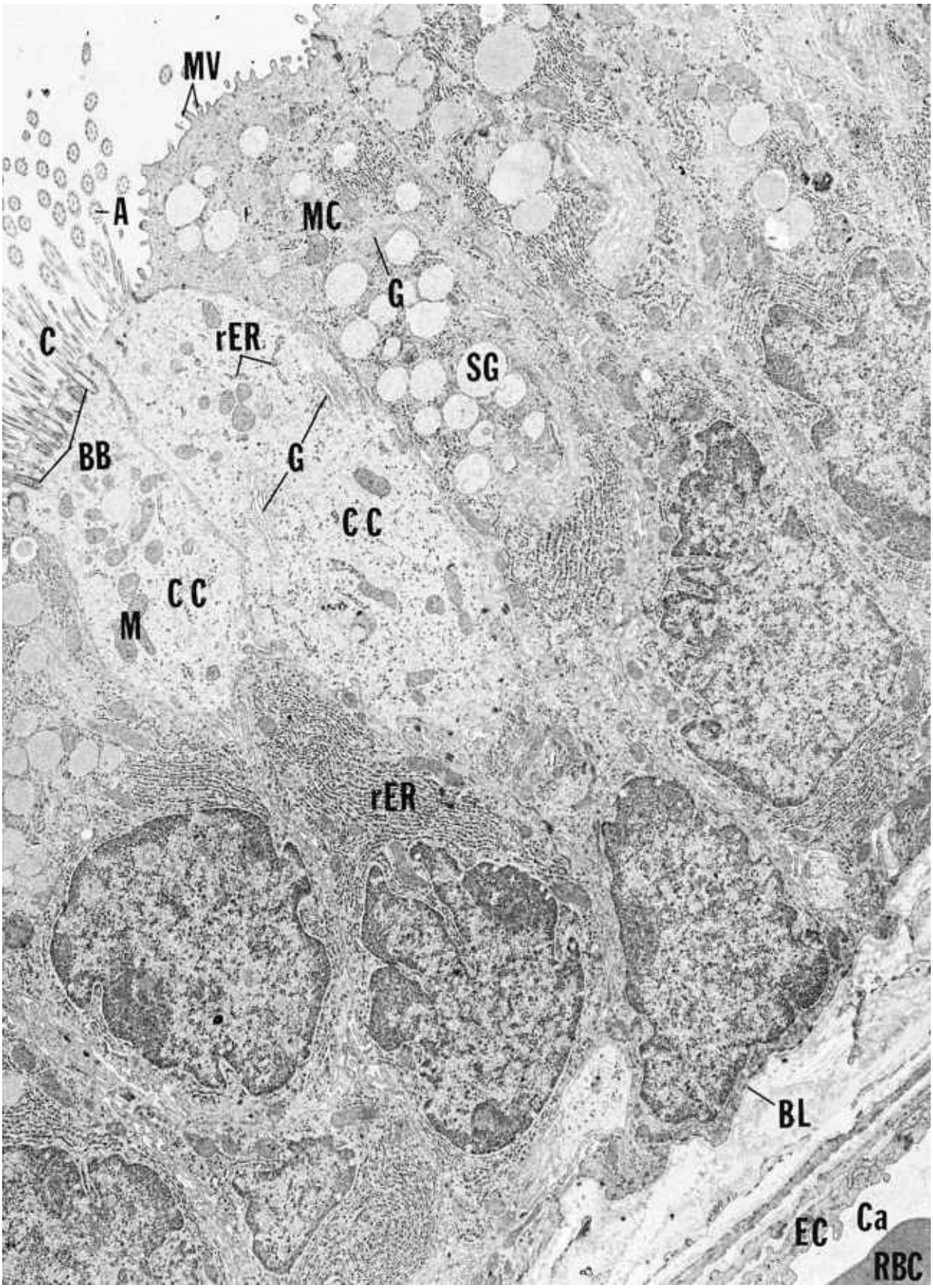
MV
A
MC
G
C
rER
SG
BB
G
CC
CC
M
rER
BL
EC
Ca
RBC

FIGURE 1

PLATE 2-4 Epithelial Junctions, Electron Microscopy

FIGURE 1 Epithelial junction. Human. Electron microscopy. ×27,815.

This electron micrograph represents a thin section of an intercellular canaliculus between clear cells of a human eccrine sweat gland stained with ferrocyanide-reduced osmium tetroxide. A tight junction (*arrows*) separates the lumen of the **intercellular canaliculus** (IC) from the basolateral intercellular space. Observe the **nucleus** (N). (From Briggman JV, Bank HL, Bigelow JB, Graves JS, Spicer SS. Structure of the tight junctions of the human eccrine sweat gland. Am J Anat 1981;162:357–368.)

FIGURE 2 Epithelial junction. Zonula occludens. Human. Electron microscopy. ×83,700.

This is a freeze fracture replica of an elaborate tight junction along an intercellular canaliculus between two clear cells. Note the smooth transition from a region of wavy, nonintersecting, densely packed junctional elements to an area of complex anastomoses. At the step fracture (*arrows*), it can be seen that the pattern of ridges on the E-face corresponds to that of the grooves on the P-face of the plasma membrane of the adjacent clear cell. In certain areas (*arrowheads*), several of the laterally disposed, densely packed junctional elements are separated from the luminal band. The direction of platinum shadowing is indicated by the *circled arrow*. (From Briggman JV, Bank HL, Bigelow JB, Graves JS, Spicer SS. Structure of the tight junctions of the human eccrine sweat gland. Am J Anat 1981;162:357–368.)

Zonulae occludentes

KEY			
IC	intercellular canaliculus	**N**	nucleus

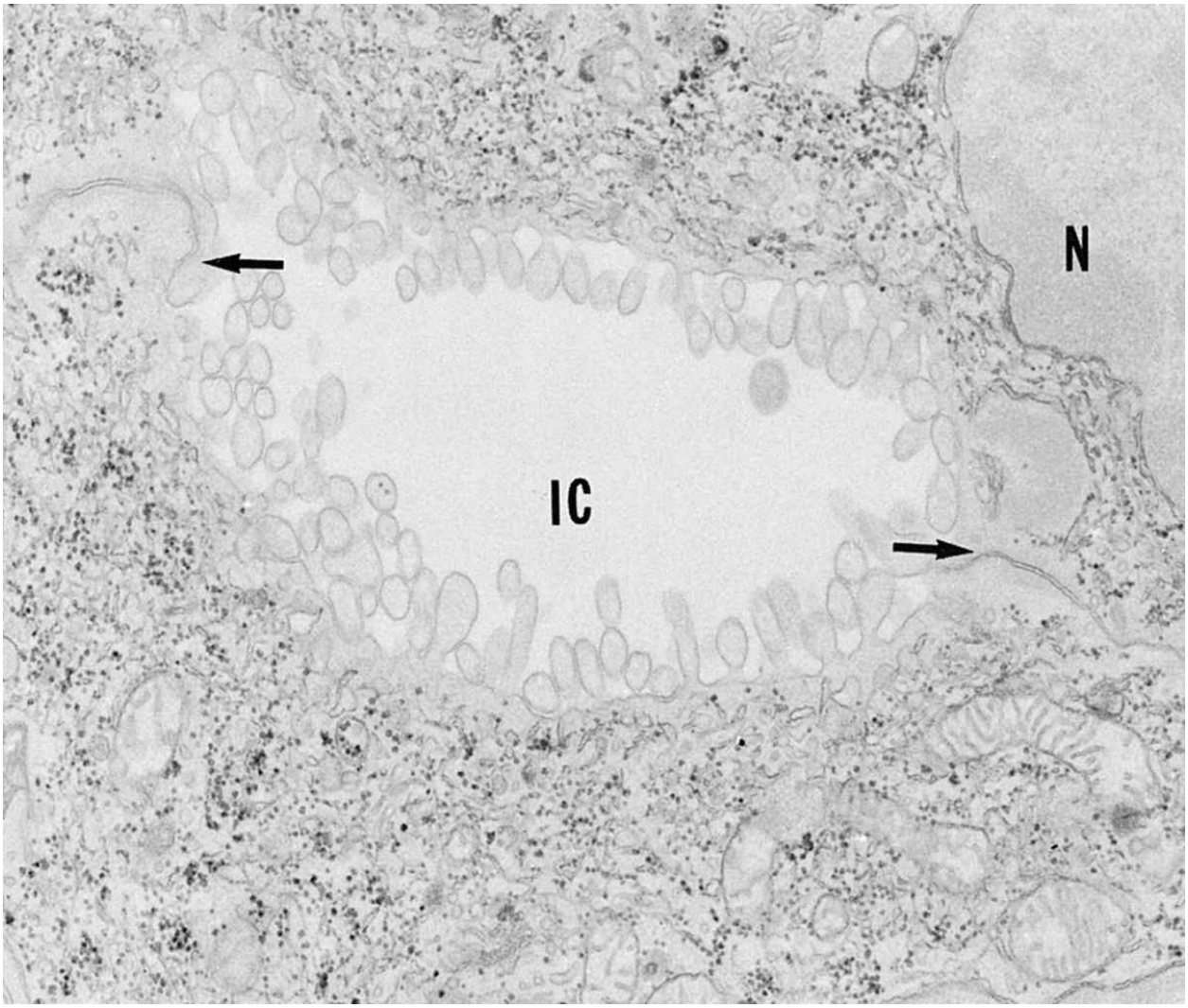

FIGURE 1

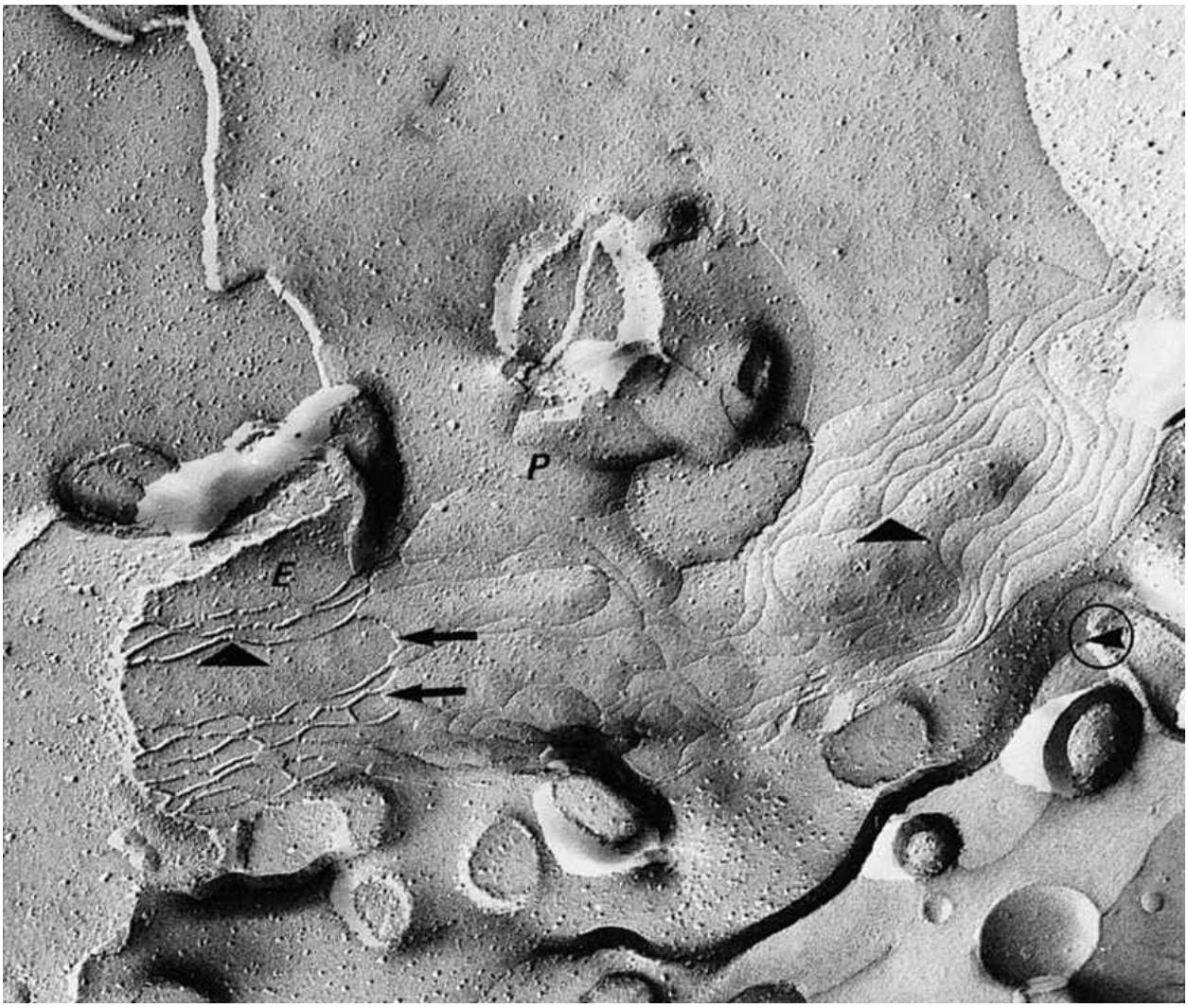

FIGURE 2

PLATE 2-5 Glands

FIGURE 1 Goblet cells. Ileum. Monkey. Plastic section. ×270.

Goblet cells are unicellular exocrine glands that are found interspersed among simple columnar and pseudostratified columnar epithelia. This photomicrograph of an ileal villus displays numerous **goblet cells** (GC) located among the **simple columnar epithelial cells** (EC). The brush border (*arrowhead*) of the columnar cells is only scantly present on the goblet cells. The expanded apical region of the goblet cell is known as the **theca** (T) and is filled with **mucin** (m), which,

when released into the lumen of the gut, coats and protects the intestinal lining. The lower right-hand corner of the simple columnar epithelium was sectioned somewhat obliquely through the nuclei of the epithelial cells, producing the appearance of a stratified epithelium (*asterisk*). Looking at the epithelium above the *double arrows*, however, it is clearly simple columnar. The occasional **round nuclei** (rN) are those of lymphocytes migrating through the epithelium into the **lumen** (L). Figure 2 is a higher magnification of the *boxed area*.

FIGURE 2 Goblet cells. Ileum. Monkey. Plastic section. ×540.

This photomicrograph is a higher magnification of the *boxed area* of the previous figure, demonstrating the light microscopic morphology of the goblet cell. The **mucinogen** (m) in the expanded **theca** (T) of the goblet cell has been partly precipitated and dissolved during the dehydration procedure. The **nucleus** (N) of the goblet cell is relatively dense due to the condensed chromatin. Between the nucleus and the theca is the **Golgi zone** (GZ), where the protein product of the cell is modified and packaged into secretory granules for delivery. The **base** (b) of the goblet cell is slender, almost as if it were "squeezed in" between neighboring columnar epithelial cells, but it touches the **basement membrane** (BM). The terminal web and brush border of the goblet cell are greatly reduced but not completely absent (*arrowheads*). The round nuclei (rN) belong to leukocytes migrating through the epithelium into the **lumen** (L) of the ileum.

FIGURE 3 Sebaceous gland. Scalp. Paraffin section. ×132.

Sebaceous glands are usually associated with hair follicles. They discharge their sebum into the follicle, although in certain areas of the body, they are present independent of hair follicles. These glands, surrounded by slender connective tissue **capsules** (Ca), are pear-shaped saccules with short ducts. Each saccule is filled with large, amorphous cells with nuclei in various states of degeneration (*arrows*). The periphery of the saccule is composed of small, cuboidal **basal cells** (BC), which act in a regenerative capacity. As the cells move away from the periphery of the saccule, they enlarge and increase their cytoplasmic **fat** (f) content. Near the duct, the entire cell degenerates and becomes the **secretion** (se). Therefore, sebaceous glands are classified as simple, branched, acinar

glands with a holocrine mode of secretion. **Smooth muscles** (M), arrector pili, are associated with sebaceous glands. Observe the **secretory** (s) and **duct** (D) portions of a sweat gland above the sebaceous gland.

FIGURE 4 Eccrine sweat glands. Skin. Paraffin section. ×270.

Eccrine sweat glands are the most numerous glands in the body, and they are extensively distributed. The glands are simple, unbranched, coiled tubular, and producing a watery solution. The **secretory portion** (s) of the gland is composed of a simple cuboidal type of epithelium with two cell types, a lightly staining cell that makes up most of the secretory portion, and a darker staining cell that usually cannot be distinguished with the light microscope. Surrounding the secretory portion are **myoepithelial cells** (MC), which, with their numerous branching processes, encircle the secretory tubule and assist in expressing the fluid into the ducts. The **ducts** (D) of sweat glands are composed of a stratified cuboidal type of epithelium, whose cells are smaller than those of the secretory unit. In histologic sections, therefore, the ducts are always darker than the secretory units. The large, empty-looking spaces are **adipose** (fat) **cells** (AC). Note the numerous small blood vessels (*arrows*) in the vicinity of the sweat gland.

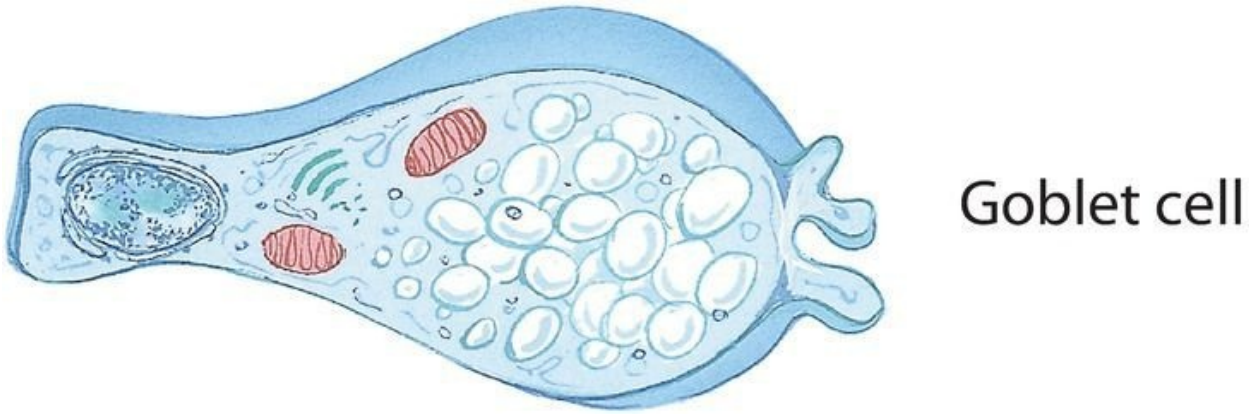

KEY

AC	adipose cell		epithelial cell	**MC**	myoepithelial cell
b	base	**f**	fat	**N**	nucleus
BC	basal cell	**GC**	goblet cell	**rN**	round nucleus
BM	basement membrane	**GZ**	Golgi zone	**s**	secretory
Ca	capsule	**L**	lumen	**se**	secretion
D	duct	**M**	smooth muscle	**T**	theca
EC	simple columnar	**m**	mucinogen		

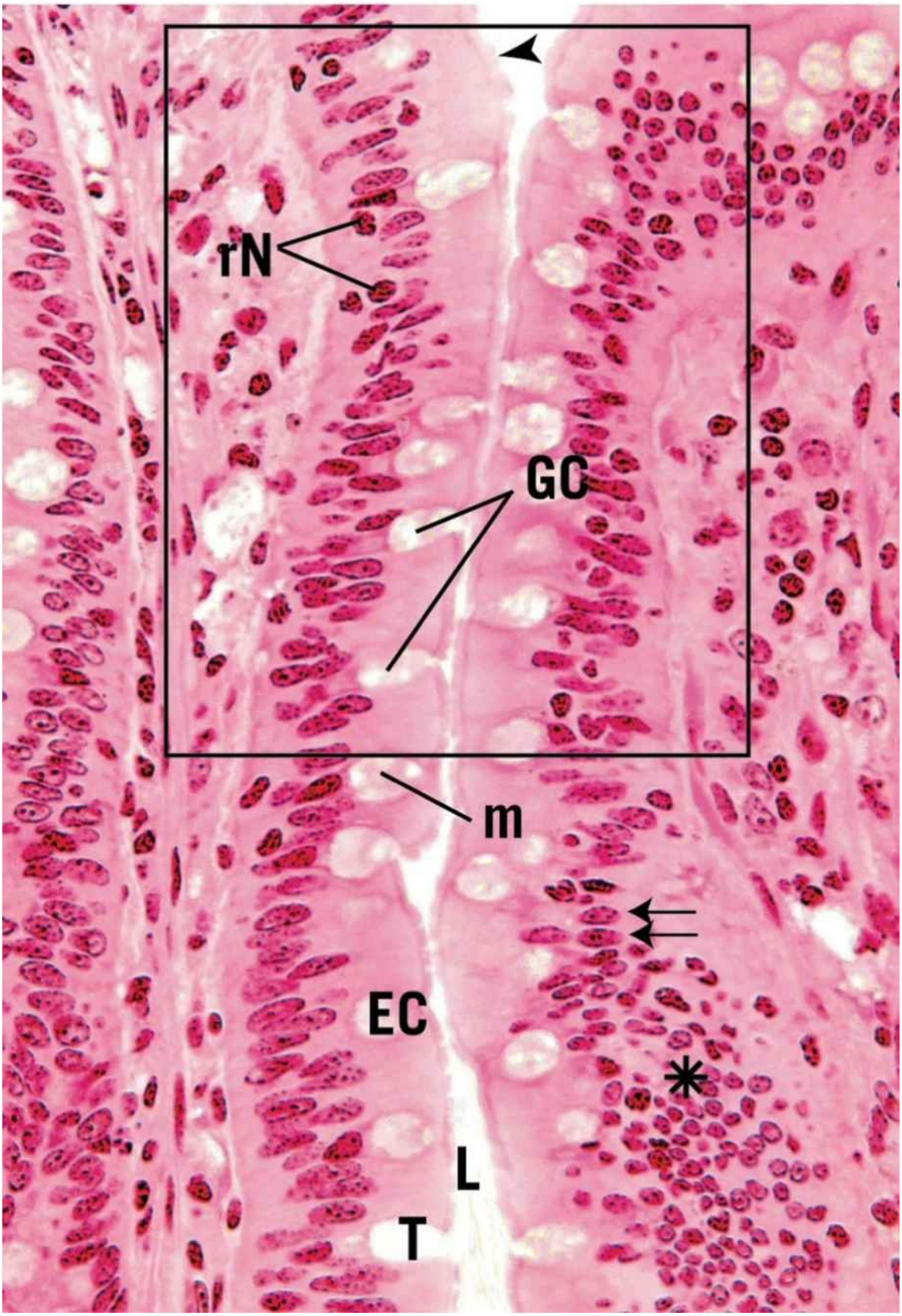
rN
GC
m
EC
L
T

FIGURE 1

L
m
GZ
b
T
N
BM
rN

FIGURE 2

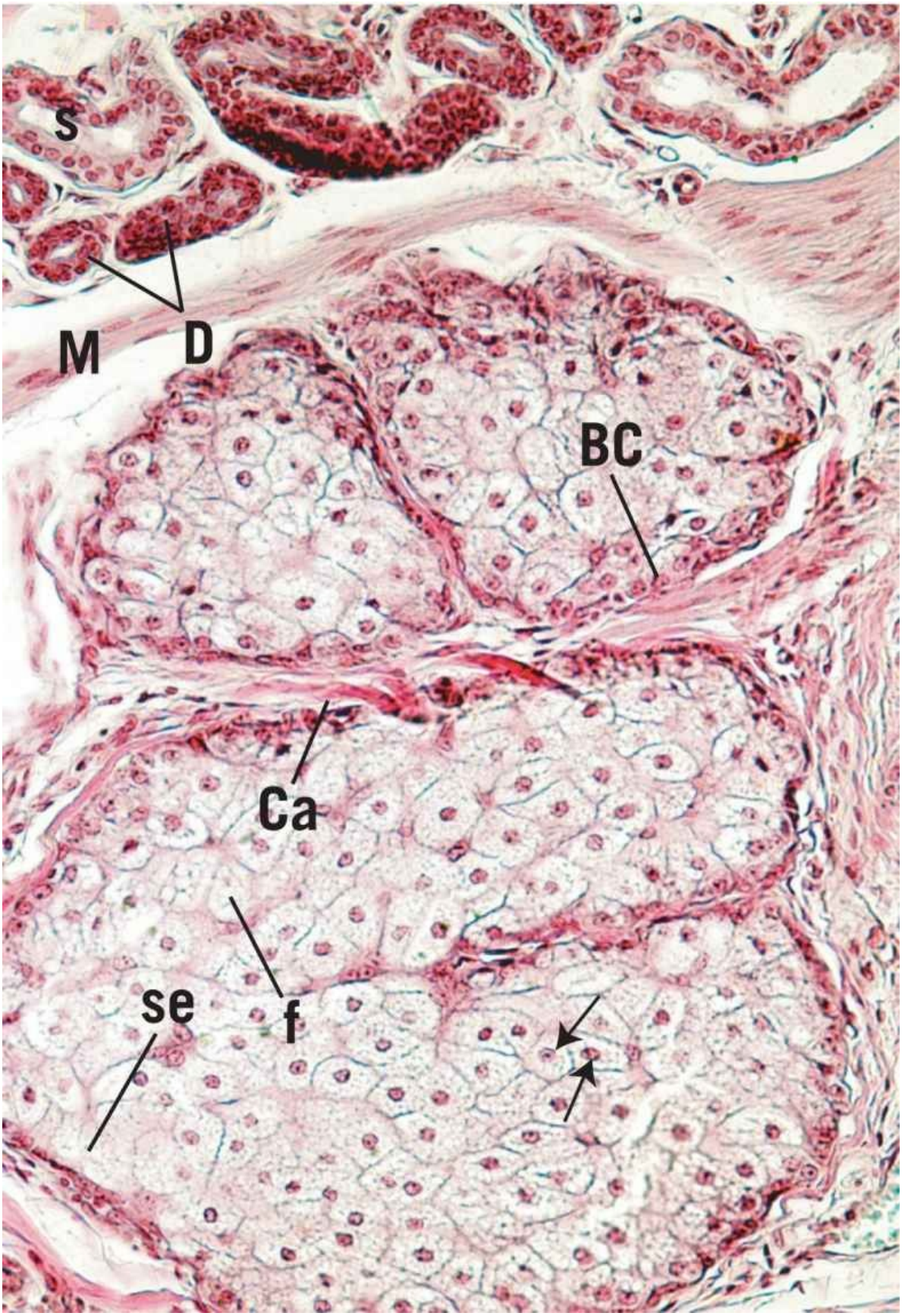
S
M
D
BC
Ca
se
f

FIGURE 3

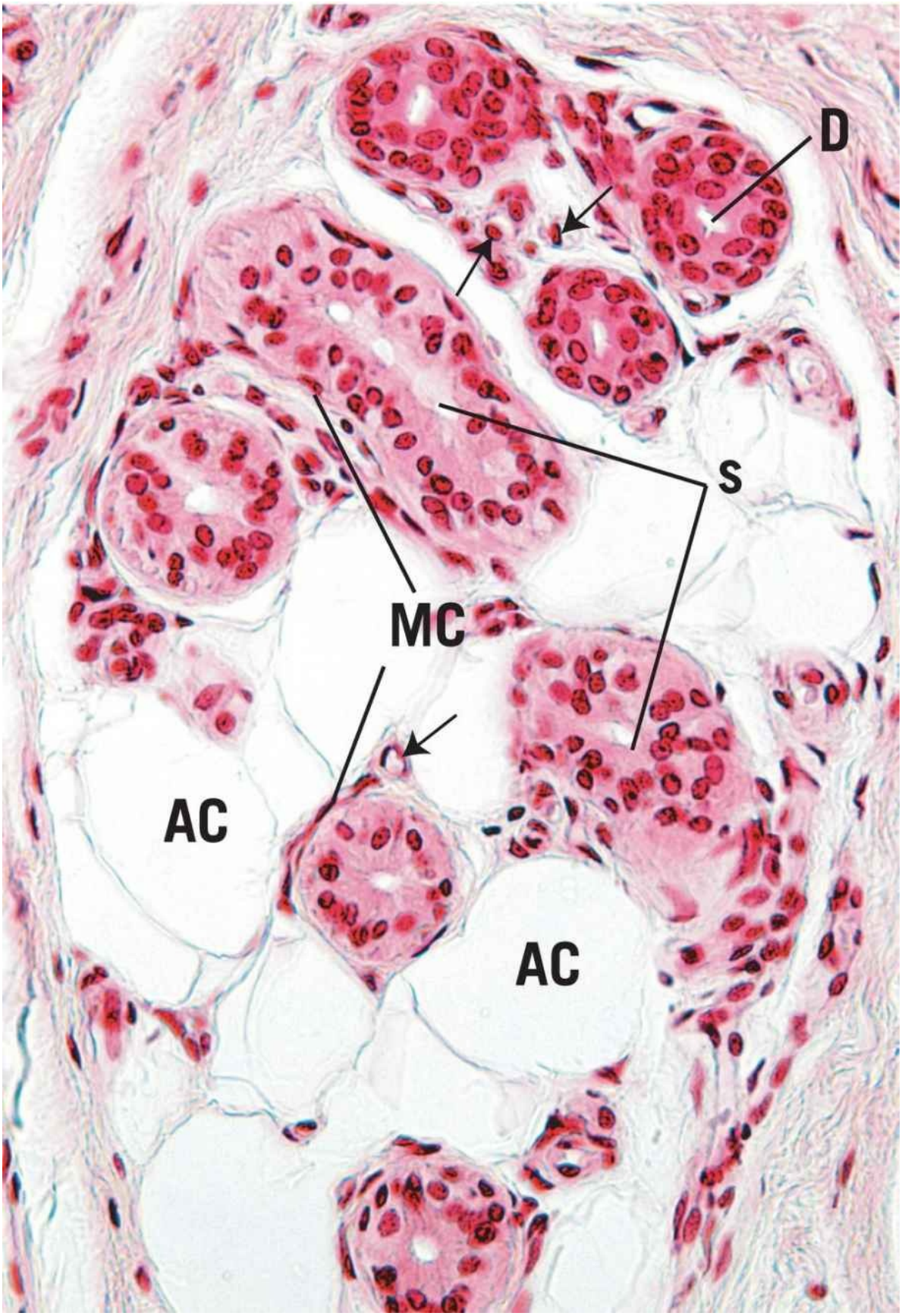
D
S
MC
AC
AC

FIGURE 4

PLATE 2-6 Glands

FIGURE 1 Compound tubuloacinar (alveolar) serous gland. Pancreas. Monkey. Plastic section. ×540.

This is a photomicrograph of the exocrine portion of the pancreas, a compound tubuloacinar (alveolar) serous gland. The duct system of this gland will be studied in Chapter 15 on the Digestive System. Only its secretory cells will be considered at this point. Each acinus, when sectioned well, presents a round appearance with a small central **lumen** (L), with the secretory cells arranged like a pie cut into pieces. The **connective tissue** (CT) investing each acinus is flimsy in the pancreas. The secretory cells are more or less trapezoid-shaped, with a round, basally situated **nucleus** (N). The cytoplasm contains numerous **zymogen granules** (ZG), which are the membrane-bound digestive enzymes packaged by the Golgi apparatus.

FIGURE 2 Compound tubuloacinar (alveolar) mucous glands. Soft palate. Paraffin section. ×132.

The compound tubuloacinar glands of the palate are purely mucous and secrete a thick, viscous fluid. The secretory acini of this gland are circular in section and are surrounded by fine **connective tissue** (CT) elements. The **lumina** (L) of the mucous acini are clearly distinguishable, as are the trapezoid-shaped **parenchymal cells** (PC), which manufacture the viscous fluid. The **nuclei** (N) of the trapezoid-shaped cells are dark, dense structures that appear to be flattened against the basal cell membrane. The cytoplasm has an empty, frothy appearance, which stains a light grayish-blue with hematoxylin and eosin.

FIGURE 3 Compound tubuloacinar (alveolar) mixed gland. Sublingual gland. Monkey. Plastic section. ×540.

The sublingual gland is a mostly mucous, compound tubuloacinar gland that contains many mucous tubules and acini. These profiles of mucous acini are well represented in this photomicrograph. Note the open **lumen** (L) bordered by several trapezoid-shaped cells whose lateral plasma membranes are clearly evident (*double arrows*). The **nuclei** (N) of these mucous cells appear to be flattened against the basal plasma membrane and are easily distinguishable from the round nuclei of the cells of serous acini. The cytoplasm appears to possess numerous vacuole-like structures that impart a frothy appearance to the cell. The serous secretions of this gland are derived from the few serous cells that appear to cap the mucous units, known as **serous demilunes** (SD). The secretory products of the serous demilunes gain entrance to the lumen of the secretory unit via small intercellular spaces between neighboring mucous cells.

FIGURE 4 Compound tubuloacinar (alveolar) mixed gland. Submandibular gland. Monkey. Plastic section. ×540.

The submandibular gland is a compound tubuloacinar gland that produces a mixed secretion, as does the sublingual gland of the previous figure. However, this gland contains many purely **serous acini** (SA) and very few purely mucous ones, namely, because the mucous acini are capped by **serous demilunes** (SD). Also, this gland possesses an extensive system of **ducts** (D). Note that the cytoplasm of the serous cells appears to be blue when stained with hematoxylin and eosin. Also notice that the lumina of the acini are so small that they are not apparent, whereas those of mucous units (L) are obvious. Observe the difference in the cytoplasms of serous and mucus-secreting cells as well as the density of the nuclei of individual cells. Finally, note that the lateral cell membranes (*arrows*) of mucus-producing cells are clearly delineated, whereas those of the serous cells are very difficult to observe.

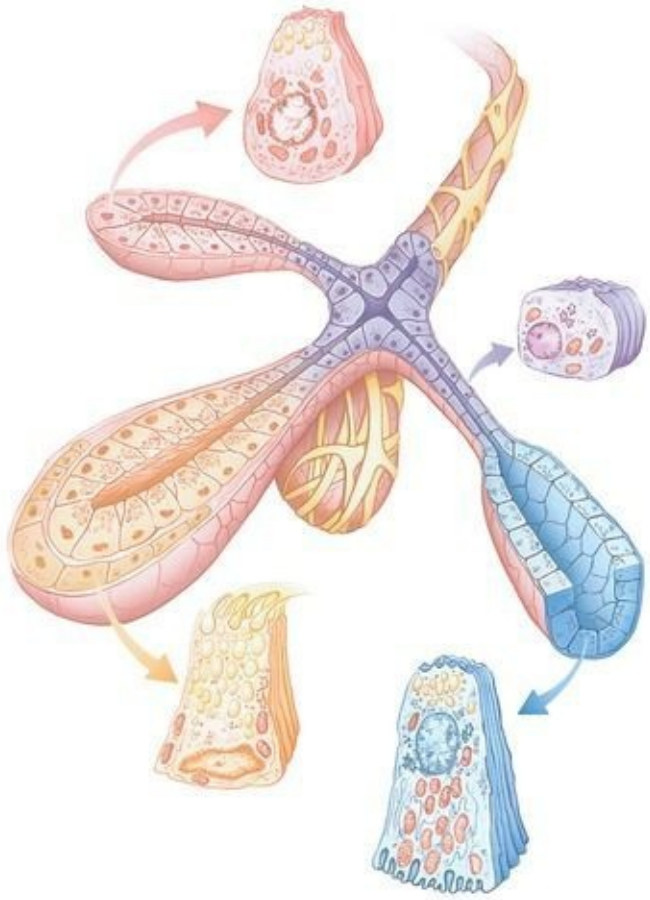

Salivary gland

KEY					
CT	connective tissue	**N**	nucleus	**SD**	serous demilunes
D	duct	**PC**	parenchymal cell	**ZG**	zymogen granules
L	lumen	**SA**	serous acini		

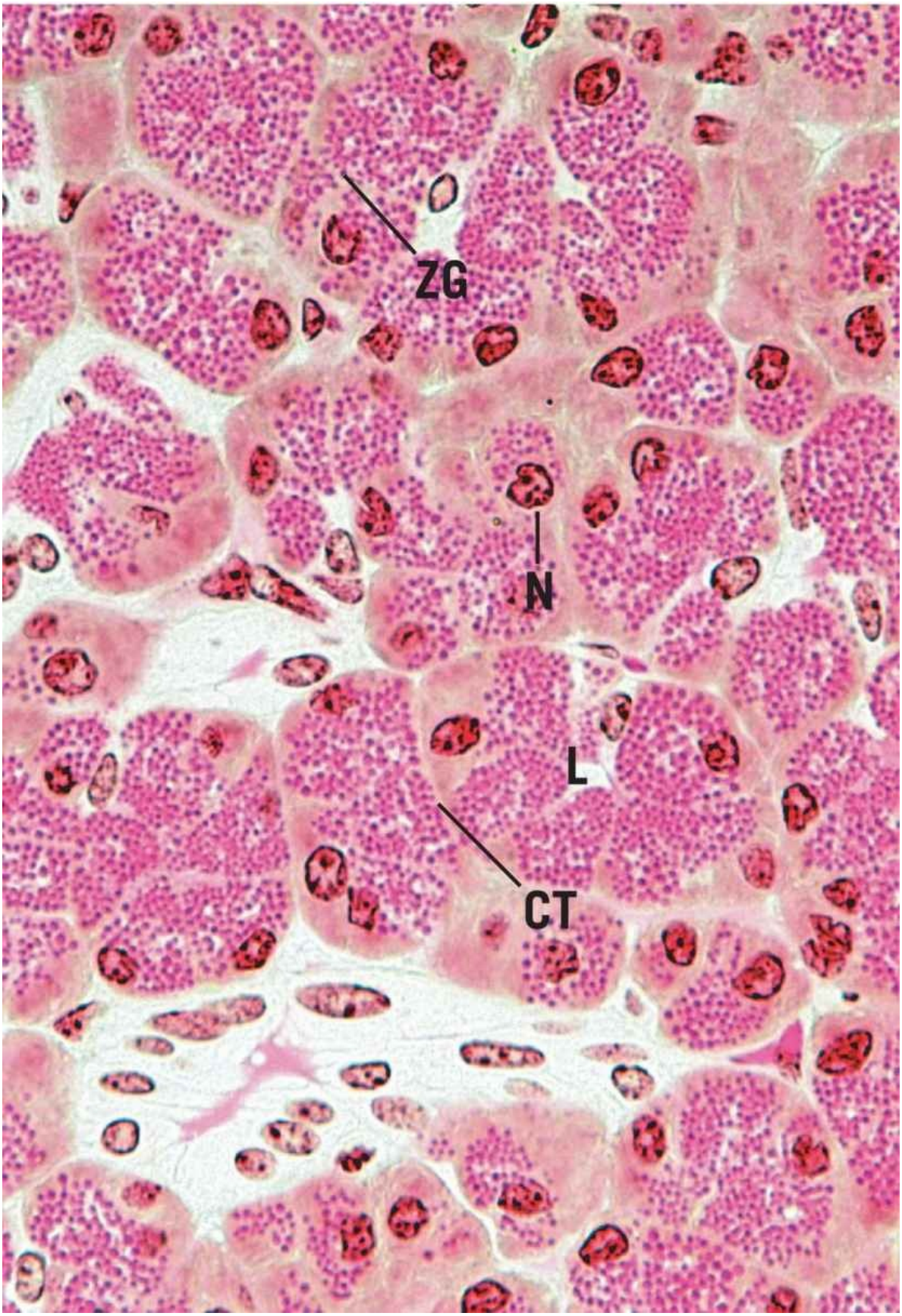
ZG
N
L
CT

FIGURE 1

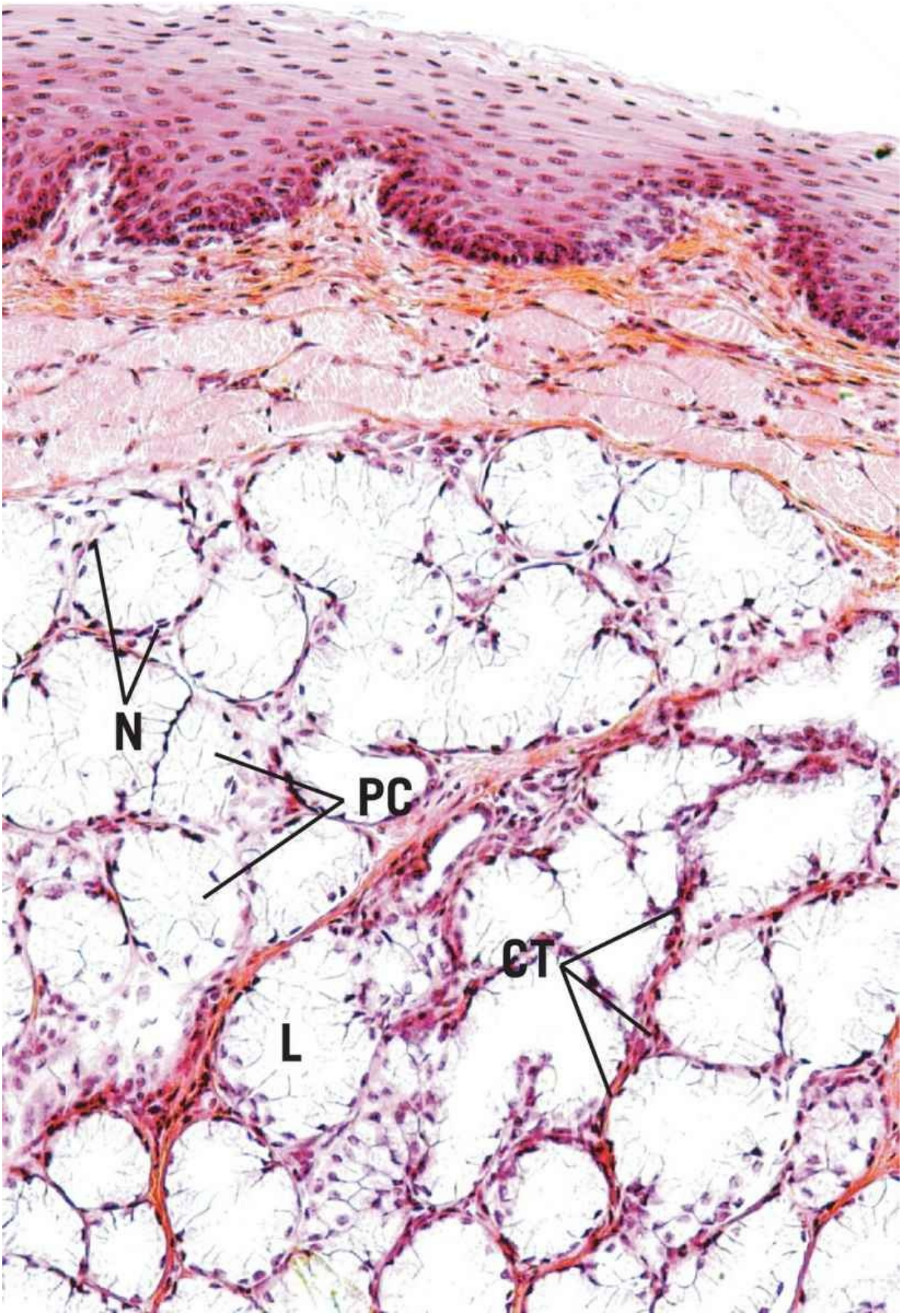
N
PC
CT
L

FIGURE 2

SD
N
L

FIGURE 3

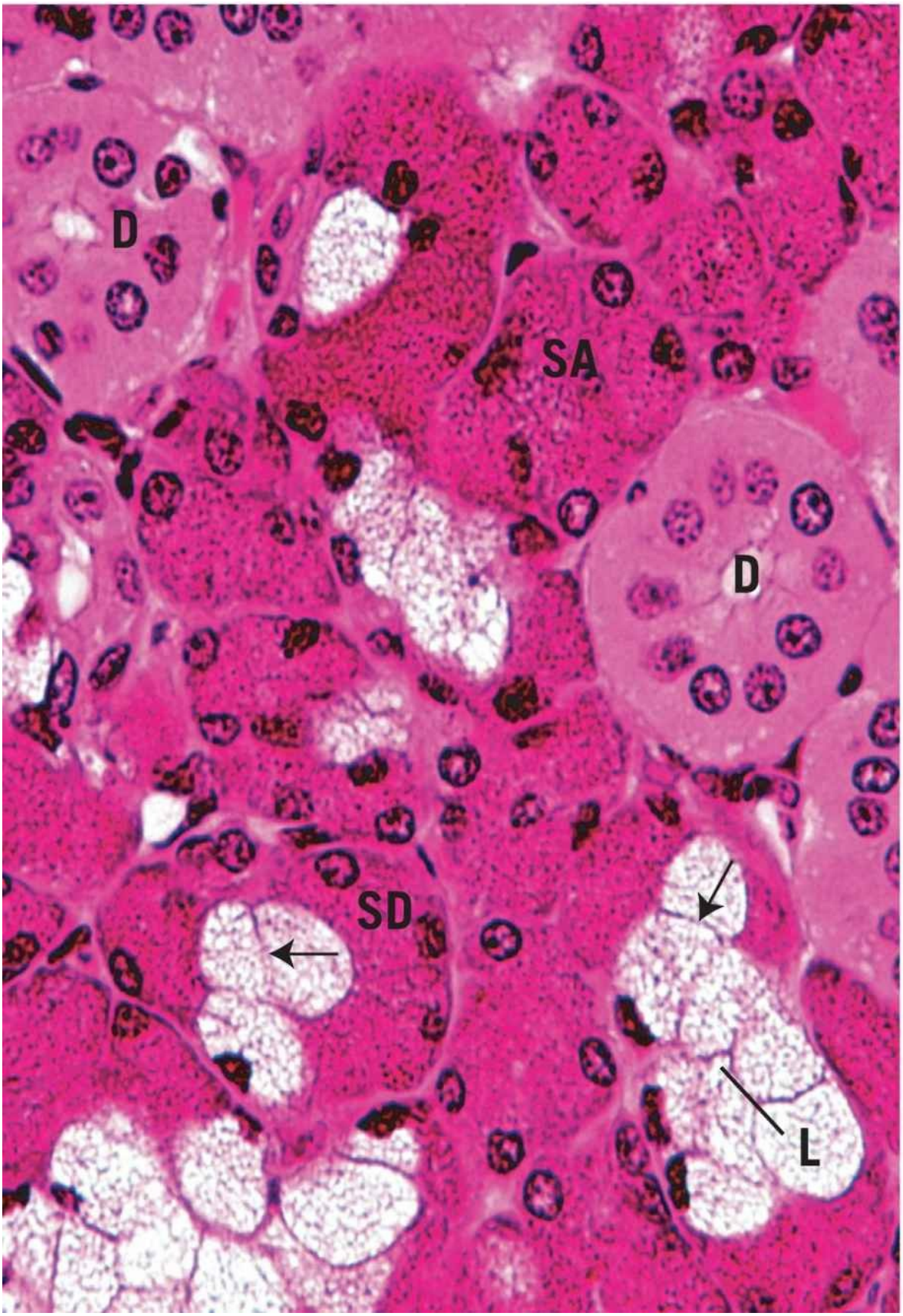
D
SA
D
SD
L

FIGURE 4

Selected Review of Histologic Images

REVIEW PLATE 2-1

FIGURE 1 Stratified squamous keratinized epithelium. Human glabrous skin. Paraffin section. ×270.

This photomicrograph of glabrous skin shows the **keratin** (K) sloughing off the free surface of the stratified squamous keratinized epithelium. Note that a **basement membrane** (BM) separates the epidermis from the dermis. Also observe the rete apparatus as evident from the presence of **epithelial ridges** (R) that interdigitate with **dermal ridges** (D) of the dermis.

FIGURE 2 Trachea. l.s. Monkey. Paraffin section. ×270.

The **lumen** (L) of the trachea is lined by a **pseudostratified ciliated columnar epithelium** (E), which overlies the **lamina propria** (LP). The hyaline cartilage **C-ring** (CR) is the skeleton of the trachea, which maintains its patency. The dense irregular collagenous connective tissue **perichondrium** (PC) of the C-ring invests the entire hyaline cartilage. This section was taken from an area near the open ends of the C-ring, where the trachealis muscle, a **smooth muscle** (SM), fills in the gap.

FIGURE 3 Sebaceous gland. Human glabrous skin. Paraffin section. ×540.

This photomicrograph is a high magnification of a sebaceous gland displaying its **capsule** (Ca) as well as the regenerative **basal cells** (BC) that are responsible for the maintenance of the gland by providing new cells that replace the sebum-forming cells of the gland. **Sebum** (Se) collects in vesicles that fuse as the cell degenerates, and the entire dead cell is expressed as the secretory product of this holocrine gland. Observe that as the cell degenerates, its nucleus becomes more and more **pyknotic** (*arrows*).

FIGURE 4 Pancreas including an islet of Langerhans. Human. Paraffin section. ×132.

This photomicrograph displays both the exocrine and the endocrine portions of the human pancreas where the **islets of Langerhans** (IL) constitute the endocrine portion. The **connective tissue** (CT) of the pancreas not only subdivides it into lobes and lobules but also conveys its vascular supply as well as the system of ducts that deliver the exocrine secretions of the acinar cells of the **serous acini** (Ac) and of the centroacinar cells and intercalated ducts into the duodenum. This particular duct is composed of a stratified cuboidal epithelium.

KEY

Ac	serous acini	**D**	dermal ridges	**K**	keratin
BC	basal cell	**E**	pseudostratified ciliated columnar epithelium	**PC**	perichondrium
BM	basement membrane			**R**	epithelial ridges
Ca	capsule	**IL**	islets of Langerhans	**Se**	sebum
CR	C-ring	**L**	lumen	**SM**	smooth muscle
CT	connective tissue	**LP**	lamina propria		

FIGURE 1

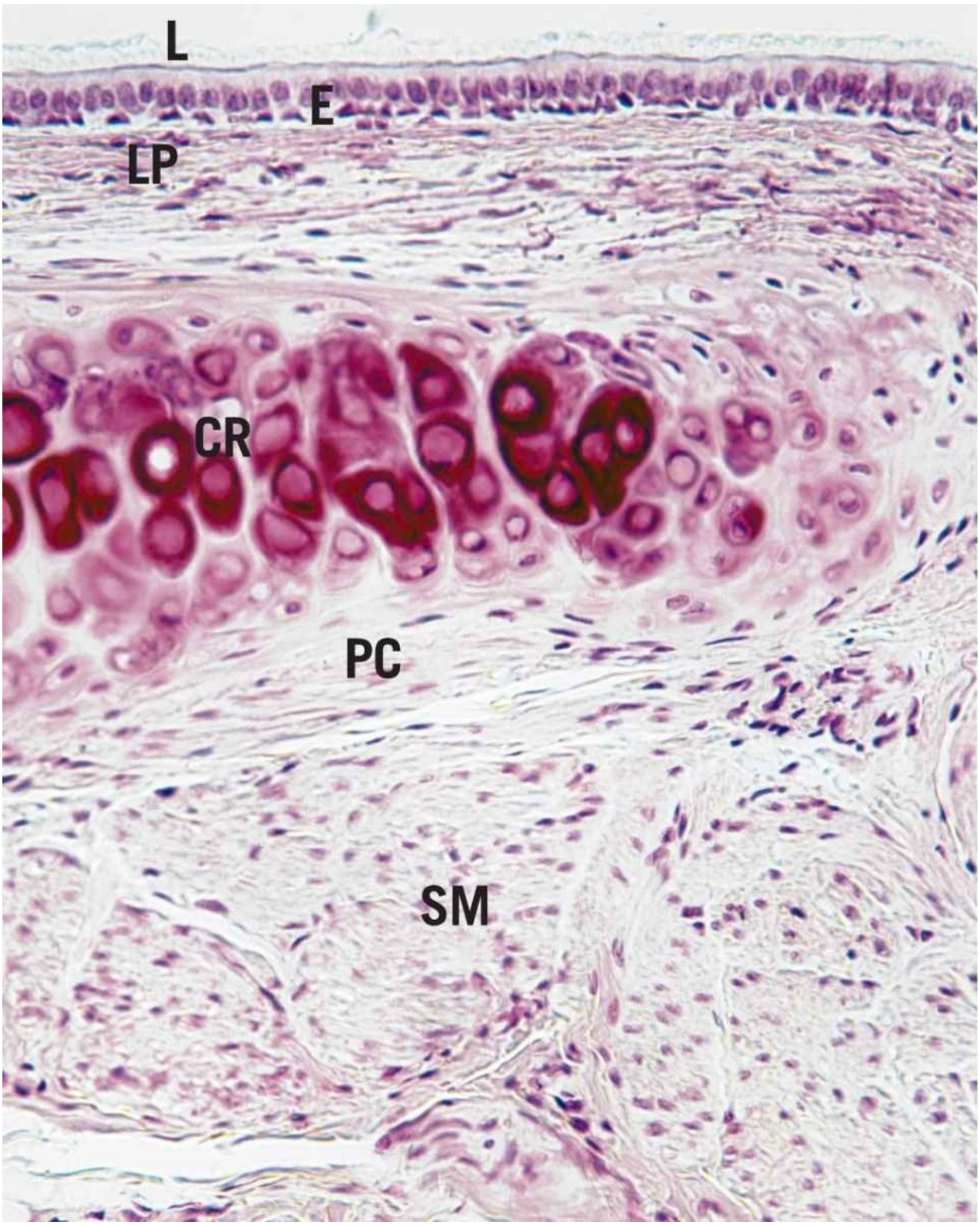

FIGURE 2

FIGURE 3

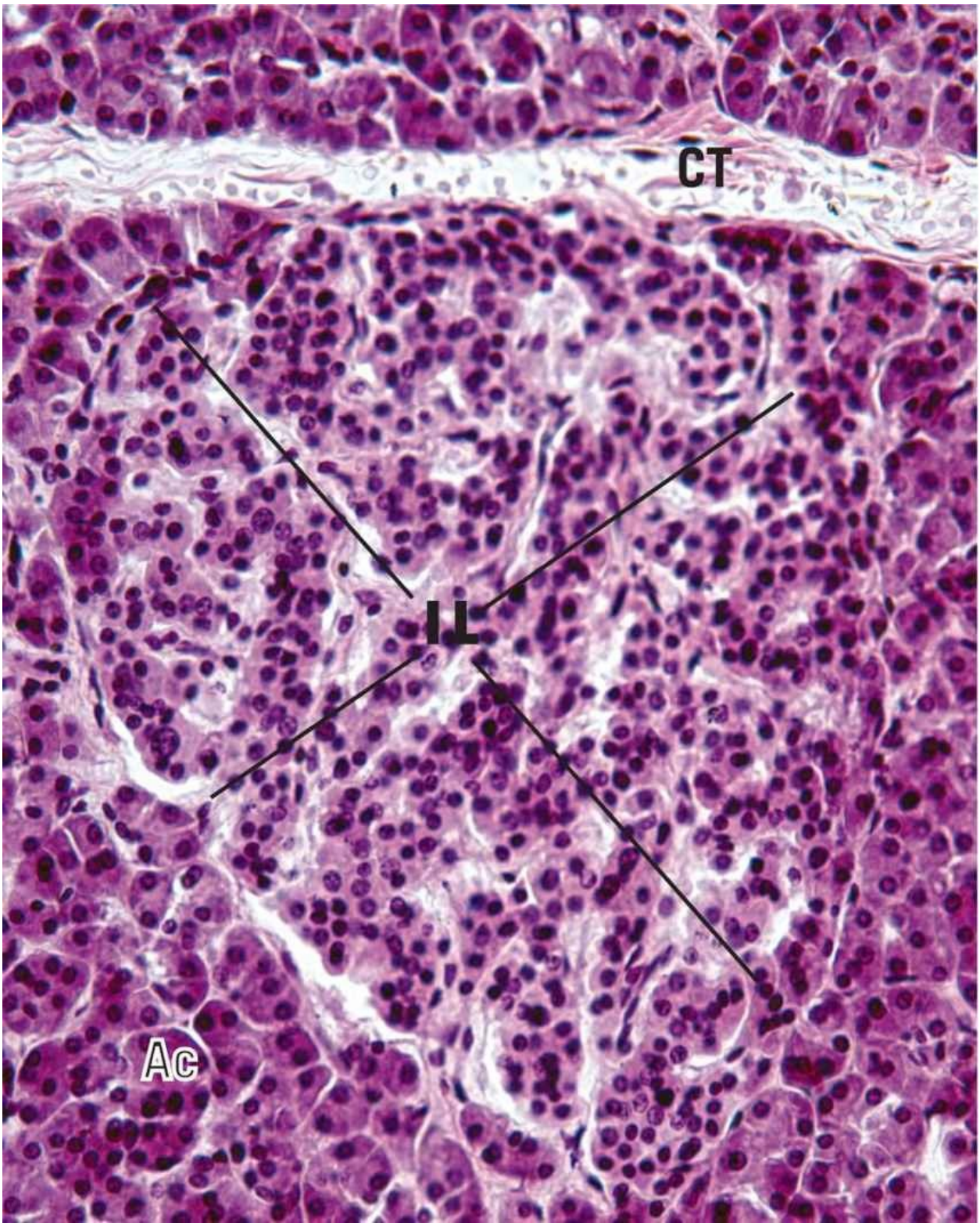

FIGURE 4

Summary of Histologic Organization

I. EPITHELIUM

A. Types

1. Simple Squamous

Single layer of uniform flat cells.

2. Simple Cuboidal

Single layer of uniform cuboidal cells.

3. Simple Columnar

Single layer of uniform columnar cells.

4. Pseudostratified Columnar

Single layer of cells of varied shapes and heights.

5. Stratified Squamous

Several layers of cells whose superficial layers are flattened. These may be nonkeratinized, parakeratinized, or keratinized.

6. Stratified Cuboidal

Two or more layers of cells whose superficial layers are cuboidal in shape.

7. Stratified Columnar

Two or more layers of cells whose superficial layers are columnar in shape.

8. Transitional

Several layers of cells, characterized by large, dome-shaped cells at the free surface, that help maintain the integrity of the epithelium during distention of the various components of the urinary tract.

B. General Characteristics

1. Free Surface Modifications

Cells may possess **microvilli** (brush border, striated border), short finger-like projections that increase the surface area of the cell; **stereocilia** (long anastomosing microvilli), which are found almost exclusively in the epididymis; and **cilia**, which are long, motile projections of the cell with a 9 + 2 microtubular substructure (**axoneme**).

2. Lateral Surface Modifications

For the purposes of adhesion, the cell membranes form junctional complexes involving the lateral plasmalemma of contiguous cells. These junctions are known as **desmosomes** (maculae adherentes), **zonulae occludentes**, and **zonulae adherentes**. For the purpose of intercellular communication, the lateral cell membranes form **gap junctions (nexus, septate junctions)**.

3. Basal Surface Modifications

The basal cell membrane that lies on the basement membrane forms **hemidesmosomes** to assist the cell to adhere to the underlying connective tissue.

4. Basement Membrane

The **basement (basal) membrane** of light microscopy is composed of an epithelially derived **basal lamina** (which has two parts, **lamina densa** and **lamina lucida**) and a **lamina reticularis** derived from connective tissue, which may be absent.

II. GLANDS

A. Exocrine Glands

Exocrine glands, which deliver secretions into a system of ducts to be conveyed onto an epithelial surface, may be **unicellular** (goblet cells) or **multicellular**.

Multicellular glands may be classified according to the branching of their **duct system**. If the ducts are not branched, the gland is **simple**; if they are branched, the gland is **compound**. Moreover, the three-dimensional shape of the secretory units may be **tubular**, **acinar (alveolar)**, or a combination of the two, namely, **tubuloacinar (tubuloalveolar)**. Additional criteria include (1) the **type** of secretory product produced (**serous** [parotid, pancreas], **mucous** [palatal

glands], and **mixed** [sublingual, submandibular], possessing serous and mucous acini and **serous demilunes**) and (2) the **mode of secretion** (**merocrine** [only the secretory product is released, as in the parotid gland], **apocrine** [the secretory product is accompanied by some of the apical cytoplasm, as perhaps in mammary glands], and **holocrine** [the entire cell becomes the secretory product, as in the sebaceous gland, testes, and ovary]). Glands are subdivided by connective tissue septa into lobes and lobules, and the ducts that serve them are interlobar, intralobar, interlobular, and intralobular (striated, intercalated).

Myoepithelial (basket) cells are ectodermally derived myoid cells that share the basement lamina of the glandular parenchyma. These cells possess long processes that surround secretory acini and, by occasional contraction, assist in the delivery of the secretory product into the system of ducts.

C. Endocrine Glands

Endocrine glands are ductless glands that release their secretion into the bloodstream. These glands are described in Chapter 10.

CHAPTER 3

CONNECTIVE TISSUE

CHAPTER OUTLINE

GRAPHICS

Graphic 3-1	Collagen p. 70
Graphic 3-2	Connective Tissue Cells p. 71

TABLES

Table 3-1	Types of Glycosaminoglycans (GAGs) p. 62
Table 3-2	Mast Cell Factors and Functions p. 63
Table 3-3	Function and Location of the Most Common Collagen Types p. 65
Table 3-4	Adipokines Produced by Unilocular Adipose Tissue p. 67

PLATES

Plate 3-1	Embryonic and Connective Tissue Proper I p. 72
Figure 1	Loose (areolar) connective tissue
Figure 2	Mesenchymal connective tissue
Figure 3	Mucous connective tissue. Umbilical cord. Human
Figure 4	Reticular connective tissue. Silver stain
Plate 3-2	Connective Tissue Proper II p. 74
Figure 1	Adipose tissue. Hypodermis
Figure 2	Dense irregular collagenous connective tissue. Palmar skin
Figure 3	Dense regular collagenous connective tissue. Tendon l.s.
Figure 4	Dense regular collagenous connective tissue. Tendon x.s.
Plate 3-3	Connective Tissue Proper III p. 76
Figure 1	Dense regular elastic connective tissue l.s.
Figure 2	Dense regular elastic connective tissue x.s.
Figure 3	Elastic laminae (membranes). Aorta
Figure 4	Mast cells, plasma cells, macrophages
Plate 3-4	Fibroblasts and Collagen, Electron Microscopy (EM) p. 78
Figure 1	Fibroblast (EM)
Plate 3-5	Mast Cell, Electron Microscopy (EM) p. 79
Figure 1	Mast cell (EM)
Plate 3-6	Mast Cell Degranulation, Electron Microscopy (EM) p. 80
Figure 1	Mast cell degranulation (EM)
Plate 3-7	Developing Fat Cell Electron Microscopy (EM) p. 81
Figure 1	Developing fat cell (EM)
Review Plate 3-1 p. 82	
Figure 1	Loose (areolar) connective tissue. Paraffin section
Figure 2	Mucous connective tissue. Umbilical cord. Human. Paraffin section
Figure 3	Reticular connective tissue. Silver stain. Human. Paraffin section.
Figure 4	Adipose tissue. Human. Paraffin section
Review Plate 3-2 p. 84	
Figure 1	Dense regular collagenous connective tissue. Tendon. Paraffin. Human
Figure 2	Dense regular elastic connective tissue. Paraffin section. Human l.s.

The major structural constituents of the body are composed of connective tissue. Although seemingly diverse, structurally and functionally they possess many

shared qualities; therefore, they are considered in a single category. Most connective tissues are derived from mesoderm, which form the multipotential mesenchyme from which bone, cartilage, tendons, ligaments, capsules, blood and hematopoietic cells, and lymphoid cells develop. Functionally, connective tissues serve in support, defense, transport, storage, and repair, among others. Connective tissues, unlike epithelia, are composed mainly of

- **extracellular elements** and
- a limited number of **cells**.

They are classified mostly on the basis of their nonliving components rather than on their cellular constituents. Although the precise ordering of the various subtypes differs from author to author, the following categories are generally accepted:

- Embryonic connective tissues
  - Mesenchymal
  - Mucous
- Adult connective tissues
  - Connective tissue proper
  - Loose (areolar)
  - Reticular
  - Adipose
  - Dense irregular
  - Dense regular
    - Collagenous
    - Elastic
- Specialized connective tissues
  - Supporting tissues
    - Cartilage
    - Bone
  - Blood

Extracellular Matrix

The extracellular matrix of connective tissue proper is composed of **fibers**, **amorphous ground substance**, and **extracellular fluid (tissue fluid)**.

Three types of fibers are recognized histologically: collagen, reticular, and elastic.

- **Collagen** fibers, forming about 20% to 25% of the protein content of humans, are nonelastic and usually occur as bundles of varied thicknesses. Their basic subunits are **tropocollagen molecules**, each of which is composed of three α chains wound around each other. Tropocollagen molecules aggregate into specific staggered associations, producing a 67-nm banding, once believed to be characteristic of all collagen fibers (see Graphic 3-1). Some collagen types, such as type IV collagen, which is present in basal laminae, do not exhibit this banding characteristic.
- **Reticular fibers** (now known to be one of the types of collagen fibers) are thin, branching, carbohydrate-coated fibers composed of type III collagen that form delicate networks around smooth muscle cells, certain epithelial cells, adipocytes, nerve fibers, and blood vessels. They also constitute the structural framework of certain organs, such as the liver and the spleen.
- **Elastic fibers**, as their name implies, are highly elastic and may be stretched to about 150% of their resting length without breaking. They are composed of an amorphous protein, **elastin**, surrounded by a **microfibrillar** component, consisting of **fibrillin**. Elastic fibers do not display a periodicity and are found in regions of the body that require considerable flexibility and elasticity.

The **amorphous ground substance** constitutes the gel-like matrix in which the fibers and cells are embedded and through which extracellular fluid diffuses. Ground substance is composed of glycosaminoglycans (GAGs), proteoglycans, and glycoproteins. The major GAG constituents are **hyaluronic acid**, **chondroitin-4-sulfate**, **chondroitin-6-sulfate**, **dermatan sulfate**, **keratan sulfate I** and **II**, **heparin**, and **heparan sulfate** (Table 3-1). **Proteoglycans** are composed of a protein core to which GAGs are covalently bound. **Glycoproteins** have also been localized in connective tissue proper. These substances, especially **fibronectin** and **laminin**, appear to be essential in facilitating the attachment and migration of cells along connective tissue elements.

Table 3-1 Types of Glycosaminoglycans (GAGs)

GAGs	Sulfated	Repeating Disaccharides	Linked to Core Protein	Location
Hyaluronic acid	No	D-Glucuronic acid-beta-1,3-*N*-acetyl- D-glucosamine	No	Most connective tissue, synovial fluid, cartilage, dermis, vitreous humor, umbilical cord
Keratan sulfate I and II	Yes	Galactose-beta-1,4-*N*-acetyl-D-glucosamine-6-SO_4	Yes	Cornea (keratan sulfate I), cartilage (keratan sulfate II)
Heparan sulfate	Yes	D-Glucuronic acid-beta-1,3-*N*-acetyl galactosamine L-Iduronic acid-2 or -SO_4-beta-1,3-*N*-acetyl- D-galactosamine	Yes	Blood vessels, lung, basal lamina
Heparin (90%)	Yes	L-Iduronic acid-beta-1,4-sulfo-D-glucosamine-6-SO_4	No	Mast cell granule, liver, lung, skin
Heparin (10%)		D-Glucuronic acid-beta-1,4-*N*-acetylglucosamine-6-SO_4		
Chondroitin-4-sulfate	Yes	D-Glucuronic acid-beta-1,3-*N*-acetylgalactosamine-6-SO_4	Yes	Cartilage, bone, cornea, blood vessels
Chondroitin-6-sulfate	Yes	D-Glucuronic acid-beta-1,3-*N*-acetylgalactosamine-6-SO_4	Yes	Cartilage, Wharton's jelly, blood vessels
Dermatan sulfate	Yes	L-Iduronic acid-alpha-1,3-*N*-acetylglucosamine-4-SO_4	Yes	Heart valves, skin, blood vessels

The basement membrane, interposed between epithelia and connective tissues, is described in Chapter 2, Epithelium and Glands.

Cells

The following are cells of connective tissue proper—or, more accurately, loose (areolar) connective tissue (see Graphic 3-2).

- **Fibroblasts**, the predominant cell type, are responsible for the **synthesis** of collagen and elastic and reticular fibers and much if not all of the ground substance.
    - The morphology of these cells appears to be a function of their synthetic activities, and therefore, resting (or inactive fibroblasts) cells were often referred to as fibrocytes, a term that is rapidly disappearing from the literature.
- **Macrophages** are derived from monocytes, white blood cells that leave the bone marrow, enter blood vessels, and from there they migrate into connective tissue where they differentiate into macrophages, cells that function in ingesting (**phagocytosing**) foreign particulate matter. These cells also participate in enhancing the immunologic activities of lymphocytes.

- **Plasma cells** are the major cell type present during **chronic inflammation**. These cells are derived from a subpopulation of lymphocytes (B cells) and are responsible for the synthesis and release of humoral antibodies.
- **Mast cells** are of two types, those located in connective tissue proper in the vicinity of blood vessels (known as **connective tissue mast cells**) and those that reside in the mucosa of the digestive tract (known as **mucosal mast cells**).
    - Both cell types house numerous metachromatic granules containing pharmacologic agents (**primary mediators**, **preformed mediators**) that induce inflammatory responses.
    - Mast cells manufacture additional pharmacologic agents that, instead of being stored in secretory granules, are released as soon as they are formed (**secondary mediators**, **newly synthesized mediators**). Both types of pharmacologic agents and their functions are listed in Table 3-2.
    - The major difference between mucosal and connective tissue mast cells is that the former have **chondroitin sulfate** and the latter have **heparin** as one of the pharmacologic agents in their granules.
    - All mast cells possess receptors on their cell membranes for the **immunoglobulin IgE**. When antigens enter the body, plasma cells manufacture antibodies against the antigen, among them IgE, which then bind to the **IgE receptors** on the mast cell surface. The next time the same antigen enters the body, they bind to the IgE on the mast cell surface, and if these antibodies become cross-linked with each other, they precipitate not only the release of the primary mediators but also the secondary mediator, thereby initiating and **inflammatory response**. Unfortunately, in sensitized individuals, these cells may release their granules throughout the body instead of just locally, resulting in **anaphylactic reactions** or even in life-threatening **anaphylactic shock**.
- **Pericytes** are also associated with minute blood vessels, but much more closely than are mast cells, since they share the basal laminae of the endothelial cells.
    - Pericytes are believed to be **contractile cells**, which assist in the regulation of blood flow through the capillaries.
    - Additionally, they may also be **pluripotential cells**, which assume the responsibilities of mesenchymal cells in adult connective tissue. It is

now believed that mesenchymal cells are probably not present in the adult.

- **Fat cells** (**adipocytes**) may form small clusters or aggregates in loose connective tissue. They **store lipids** and form adipose tissue, which protects, insulates, and cushions organs of the body.
- **Leukocytes** (white blood cells) leave the bloodstream and enter the connective tissue spaces. Here they assume various functions, which are discussed in Chapters 5 and 9.

Table 3-2 Mast Cell Factors and Functions

Substance	Intracellular Source	Action
Primary Mediators		
Histamine	Granules	Vasodilator; increases vascular permeability; causes contraction of bronchial smooth muscle; increases mucus production
Heparin	Granules	Anticoagulant; inactivates histamine
Eosinophil chemotactic factor	Granules	Attractant for eosinophils to site of inflammation
Neutrophil chemotactic factor		Attractant for neutrophils to site of inflammation
Aryl sulfate	Granules	Inactivates leukotriene C4, limiting inflammatory response
Chondroitin sulfate	Granules	Binds and inactivates histamine
Neutral proteases	Granules	Protein cleavage to activate complement; increases inflammatory response
Secondary Mediators		
Prostaglandin D2	Membrane lipid	Causes contraction of bronchial smooth muscle; increases mucus secretion; vasoconstriction
Leukotrienes C4, D4, E4	Membrane lipid	Vasodilators; increases vascular permeability; contraction of bronchial smooth muscle
Bradykinins	Membrane lipid	Causes vascular permeability; responsible for pain sensation
Thromboxane A2	Membrane lipid	Causes platelet aggregation; vasoconstriction
Platelet-activating factor	Activated by phospholipase A_2	Attracts neutrophils and eosinophils; causes vascular permeability; contraction of bronchial smooth muscle

Connective Tissue Types

- **Mesenchymal** and **mucous connective tissues** are limited to the embryo.
  - Mesenchymal connective tissues consist of mesenchymal cells and fine reticular fibers interspersed in a semifluid matrix of ground substance.
  - Mucous connective tissue is more viscous in consistency, contains collagen bundles and numerous fibroblasts, and is found deep to the fetal skin and in the umbilical cord (where it is known as Wharton's jelly), surrounding the umbilical vessels.
- **Loose (areolar) connective tissue** is distributed widely, since it constitutes much of the superficial fascia and invests neurovascular bundles. The cells and intercellular elements described above help form this more or less amorphous, watery tissue.
- **Reticular connective tissue** forms a network of thin reticular fibers that constitute the structural framework of bone marrow and many lymphoid structures as well as a framework enveloping certain cells.
- **Adipose tissue** is composed of fat cells, reticular fibers, and a rich vascular

supply. There are two types of adipose tissue, white (unilocular) and brown (multilocular). The former acts as a depot for fat, a thermal insulator, and a shock absorber, whereas brown fat releases heat and is especially well represented in hibernating animals.

- **Dense irregular collagenous connective tissue** consists of coarse, almost haphazardly arranged bundles of collagen fibers interlaced with few elastic and reticular fibers. The chief cellular constituents are fibroblasts, macrophages, and occasional mast cells. The dermis of the skin and capsules of some organs are composed of dense irregular collagenous connective tissue.
- **Dense regular connective tissue** may be composed either of thick, parallel arrays of collagenous fibers, as in tendons and ligaments, or of parallel bundles of elastic fibers, as in the ligamentum nuchae, the ligamentum flava, and the suspensory ligament of the penis. The cellular constituents of both dense regular collagenous and dense regular elastic connective tissues are almost strictly limited to fibroblasts.

Histophysiology

I. EXTRACELLULAR MATRIX

A. Ground Substance

Ground substance is composed of GAGs, proteoglycans, and glycoproteins. **Glycosaminoglycans** are linear polymers of repeating disaccharides, one of which is always a **hexosamine**, whereas the other is a **hexuronic acid** (see Table 3-1). All of the GAGs, with the exception of **hyaluronic acid**, are sulfated and thus possess a predominantly **negative charge**.

Most GAGs are linked to protein cores, forming huge **proteoglycan** molecules via **bridge tetrasaccharides** that are added to the serine side chains of the protein cores as they were modified within the Golgi apparatus. Proteoglycans can be relatively small, such as **decorin** (50 kD) or quite large, such as aggrecan (30,000 kDa). Many of these proteoglycan molecules can also be linked to hyaluronic acid via **link proteins**, forming massive molecules, such as **aggregans aggregate**, forming enormous electrochemical **domains** that

attract osmotically active cations (e.g., Na^+). These huge cation-covered proteoglycans attract H_2O molecules, forming hydrated molecules that provide a gel-like consistency to connective tissue proper thereby resisting compression and slowing down the flow of extracellular fluid. This reduced flow rate permits more time for the exchange of materials by the cells and retards the spread of invading microorganisms. The sulfated GAGs include chondroitin sulfate, dermatan sulfate, heparan sulfate, heparin, and keratan sulfate. **Glycoproteins** are large polypeptide molecules with attendant carbohydrate side chains. The best characterized are laminin, fibronectin, chondronectin, osteonectin, entactin, and tenascin. Laminin and entactin are derived from epithelial cells, and tenascin is made by glial cells of the embryo, whereas the remainder are manufactured by cells of connective tissue. Many cells possess **integrins**, transmembrane proteins, with receptor sites for one or more of these glycoproteins. Moreover, glycoproteins also bind to collagen, thus facilitating cell adherence to the extracellular matrix.

B. Fibers

1. Collagen

Collagen, the most abundant of the fibers, is inelastic and is composed of a staggered array of the protein **tropocollagen**, composed of three α chains. Interestingly, every third amino acid is **glycine**, and a significant amount of **proline**, **hydroxyproline**, **lysine**, and **hydroxylysine** constitute much of the tropocollagen subunit. Since glycine is a very small amino acid, the three α chains can form a tight helix as they wrap around each other. The hydrogen bonds of hydroxyproline residues of individual α chains hold the three chains together to maintain the stability of the tropocollagen molecule; hydroxylysine residues hold the tropocollagen molecules to each other to form collagen fibrils.

Currently, there are at least 35 different known types of collagens, each designated by a Roman numeral, depending on the amino acid composition of their α chains. The most common collagens are type I (dermis, bone, capsules of organs, fibrocartilage, dentin, and cementum), type II (hyaline and elastic cartilages), type III (reticular fibers), type IV (lamina densa of the basal lamina), type V (placenta), and type VII (anchoring fibrils of the basal lamina). These 35 or so types of collagen are grouped into four different classes: **fibril-forming**, **network-forming**, **fibril-associated**, and **transmembrane collagens** (**collagen-like proteins**) (see Table 3-3). All fibril-forming collagens display a **67-nm periodicity** as the result of the specific arrangement of the tropocollagen

molecules.

Table 3-3 Function and Location of the Most Common Collagen Types

Type	Function	Location
Fibril Forming		
I	Resisting tension placed on it	Tendons and ligaments; dermis of skin, capsules of organs; bone; cementum; dentin
II	Resists tension placed on it	Hyaline and elastic cartilages
III	Constructs architectural framework	Liver; spleen; lymph nodes; smooth muscles; adipose tissue
V	Accompanies type I collagen	See type I; also placenta
VIII	May form a layer for the migration of endothelial cells and smooth muscle cells; limits the stretching ability of elastin	Endothelial basement membrane; corneal endothelium
XI	Type I and type II collagen forms around it.	See type I and type II collagens
Network Forming		
IV	Affords support and acts as a filter	Lamina densa of the basal lamina
VII	Aids in attaching the lamina densa to the lamina reticularis of the basement membrane	Anchoring fibers of the basement membranes
Fibril Associated		
IX	Combines with type II collagen	See type II collagen
XII	Combines with type I collagen	See type I collagen
Transmembrane Collagens		
XVII	Unknown	Hemidesmosome (previous name: bullous pemphigoid antigen)
XVIII	Enzymatic cleavage transforms it into angiogenesis inhibitor and endostatin	Lamina reticularis of the basement membrane

a. *Synthesis of Fibril-forming Collagens*

Synthesis of fibril-forming collagen occurs on the rough endoplasmic reticulum, where polysomes possess different mRNAs coding for the three α **chains** (**preprocollagens**). Within the rough endoplasmic reticulum (RER) cisternae, specific proline and lysine residues are **hydroxylated**, and hydroxylysine residues are **glycosylated**. Each α chain possesses **propeptides** (**telopeptides**) located at both amino and carboxyl ends. These propeptides are responsible for the precise **alignment** of the α chains, resulting in the formation of the **triple helical procollagen** molecule.

Coatomer-coated transfer vesicles convey the procollagen molecules to the **Golgi apparatus** for modification, mostly the addition of carbohydrate side chains. Subsequent to transfer to the ***trans*-Golgi network**, the **procollagen** molecule is exocytosed (via non–clathrin-coated vesicles), and the propeptides

are cleaved by the enzyme **procollagen peptidase**, resulting in the formation of tropocollagen.

Tropocollagen molecules self-assemble, forming fibrils with their characteristic 67-nm banding. Type IV collagen is composed of procollagen rather than tropocollagen subunits, hence the absence of periodicity and fibril formation in this type of collagen.

b. *Reticular Fibers*

Reticular fibers (type III collagen) are thinner than type I collagen and possess a higher content of carbohydrate moieties than do the remaining collagen types. As a result, when stained with silver stain, the silver preferentially deposits on these fibers, giving them a brown to black appearance in the light microscope.

2. Elastic Fibers

Elastic fibers may be stretched up to 150% of their resting length before breaking. They are composed of **elastin**, **fibulin-5**, **fibrillin-1**, and the inelastic **type VIII collagen**. The fibrillin-1 molecules form a hollow, cylindrical confiburation, and the soluble elastin precursor molecules, known as tropoelastin, fill the hollow core of the fibrillin-1 cylinders. As the protoelastin contact the fibrillin-1, they are converted into elastin. In some unknown fashion, fibulin-5 facilitates the formation of elastic fibers. The elasticity of elastin is due to its lysine content in that four lysine molecules, each belonging to a different elastin chain, form covalent **desmosine cross-links** with one another. These links are highly deformable and can stretch as tensile forces are applied to them, but the ability to stretch is limited by the inelastic type VIII collagen fibers. Once the tensile force ceases, the elastic fibers return to their resting length.

C. Extracellular Fluid

Extracellular fluid (tissue fluid) is the fluid component of blood, similar to plasma, that percolates throughout the ground substance, carrying nutrients, oxygen, and other blood-borne materials to cells and carbon dioxide and waste products from cells. Extracellular fluid leaves the vascular supply at the arterial end of the capillaries and returns into the circulatory system at the venous end of capillaries, the venules, and the excess fluid enters lymphatic capillaries.

II. ADIPOSE TISSUE

There are two types of adipose tissue, white (unilocular) and brown (multilocular).

A. Unilocular Adipose Tissue

Cells of **unilocular adipose tissue** store triglycerides in a single, large fat droplet that occupies most of the cell. Fat cells of adipose tissue make the enzyme **lipoprotein lipase**, which is transported to the luminal surface of the capillary endothelial cell membrane, where it hydrolyzes chylomicrons and very low density lipoproteins into fatty acids and monoglycerides, which are transported to the adipocytes, diffuse into their cytoplasm, and are reesterified into triglycerides. **Hormone-sensitive lipase**, activated by **cAMP**, hydrolyzes the stored lipids into fatty acids and glycerol, which are released from the cell as the need arises, to enter the capillaries for distribution to the remainder of the body. Recently, it has been demonstrated that unilocular adipose tissue has certain endocrine functions because its fat cells produce **adipokines** that act as hormones (Table 3-4), namely, **leptin**, **adiponectin**, and **retinol-binding protein 4**. Additionally, macrophages of unilocular adipose tissue manufacture **tumor necrosis factor alpha**, **resistin**, and **interleukin-6**.

Table 3-4 Adipokines Produced by Unilocular Adipose Tissue

Adipokine	Function
Manufactured by Adipocytes	
Leptin	Suppresses appetite
Adiponectin trimer	Suppresses appetite
Adiponectin octadecamer	Increases insulin sensitivity of muscle cells; increases liver gluconeogenesis; suppresses glucose release by the liver
Retinol-binding protein 4	Decreases insulin sensitivity of muscle cells; encourages glucose release by liver cells
Manufactured by Macrophages in Adipose Tissue	
Tumor necrosis factor-α	Principal cause of insulin resistance; suppresses fatty acid oxidation by hepatocytes
Resistin	In obese individuals, it encourages insulin resistance; increases glucose release by hepatocytes
Interleukin-6	Induces insulin resistance and uptake of glucose in muscle cells

B. Multilocular Adipose Tissue

Multilocular (brown) adipose cells are rare in the adult human, although recent studies have shown that brown adipose tissue can form in older individuals who suffer from various forms of wasting disease. They are present in the neonate as

well as in animals that hibernate. These cells possess numerous droplets of lipid in their cytoplasm and a rich supply of mitochondria. These mitochondria are capable of uncoupling oxidation from phosphorylation, and instead of producing ATP, they release heat, thus arousing the animal from hibernation.

CLINICAL CONSIDERATIONS

Keloid Formation

The body responds to wounds, including those caused by surgical intervention, by forming scars that repair the damage first with weak type III collagen that is later replaced by type I collagen, which is much stronger. Some individuals, especially African Americans, form an overabundance of collagen in the healing process, thus developing elevated scars called keloids (see Fig. C3-1). The collagen fibers in keloids are much larger, more eosinophilic—said to have a “glassy” appearance—than the normal, fibrillar, collagen. Moreover, keloids are hypocellular, although they frequently display clusters of fibroblasts distributed among the large, glassy collagen fiber bundles.

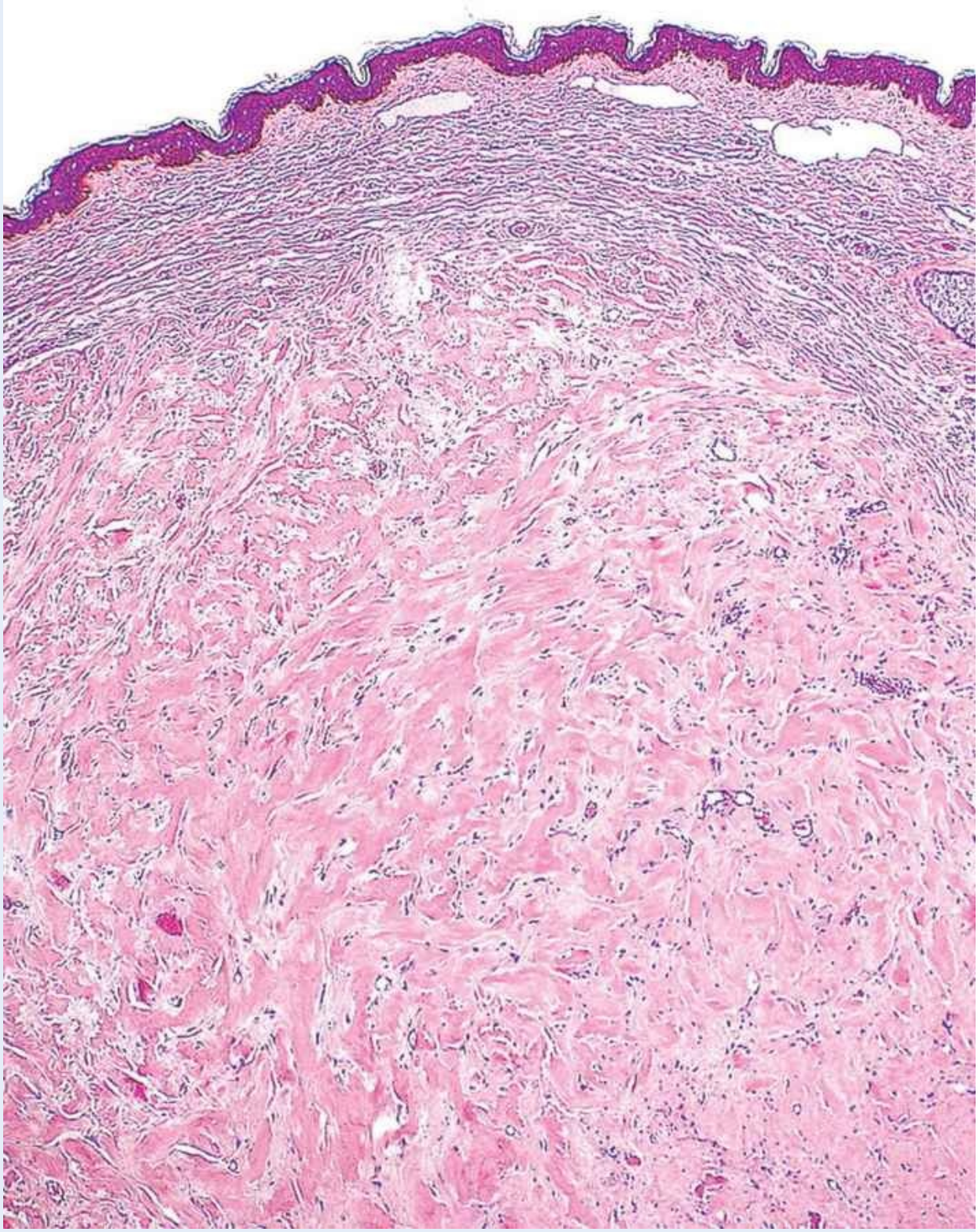

Keloid formation at the site of injury is evidenced by the excessively thick layer of the dermis whose large, eosinophilic, type I collagen fibers are clearly apparent. (Reprinted from Mills SE, et al., eds. Sternberg's Diagnostic Surgical

Pathology, 6th ed. Philadelphia: Lippincott Williams & Wilkins, 2015. p. 30, with permission.)

Scurvy

Scurvy, a condition characterized by bleeding gums and loose teeth among other symptoms, results from a vitamin C deficiency. Vitamin C is necessary for hydroxylation of proline for proper tropocollagen formation giving rise to fibrils necessary for maintaining teeth in their bony sockets.

Marfan's Syndrome

Patients with Marfan's syndrome, a genetic defect in chromosome 15 that codes for fibrillin, possess undeveloped elastic fibers in their body and are predisposed to rupture of the aorta. Histologically, the aortas of a large portion of individuals with Marfan's syndrome display *cystic medial degeneration*, a condition where the fenestrated membranes as well as the smooth muscles of the tunica media are reduced in quantity or are partially absent (see Fig. A). In individuals with a less severe condition of cystic *medial degeneration*, the fenestrated membranes are less well organized, the smooth muscle cells are fewer in number, and the connective tissue is richer in ground substance than in normal aortas (see Fig. B).

A

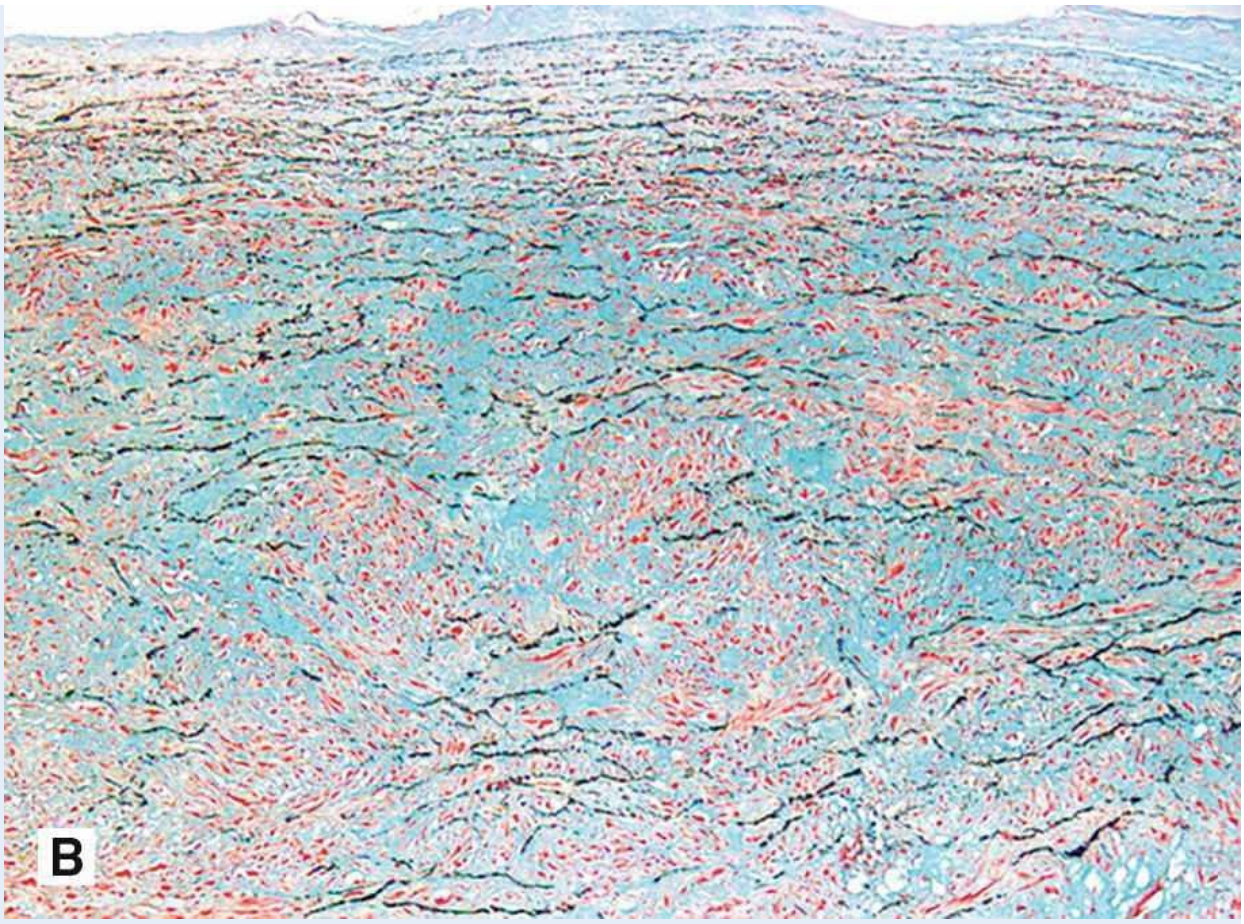

A: Cystic medial degeneration, evident in the media of this aorta from a patient exhibiting Marfan's syndrome, displays that the fenestrated membrane and smooth muscle cells have been replaced by amorphous ground substance. **B:** A less severe case of cystic medial degeneration is displayed in this patient. The tunica media evidences disorganized fenestrated membranes and smooth muscle fibers as well as an increase in the amorphous ground substance. (Reprinted from Mills SE, et al., eds. Sternberg's Diagnostic Surgical Pathology, 6th ed. Philadelphia: Lippincott Williams & Wilkins, 2015. p. 1353, with permission.)

Edema

The release of histamine and leukotrienes from mast cells during an inflammatory response elicits increased capillary permeability, resulting in an excess accumulation of extracellular fluid and, thus, gross swelling (edema).

Obesity

There are two types of obesity—hypertrophic obesity, which occurs when

adipose cells increase in size from storing fat (adult onset), and hyperplastic obesity, which is characterized by an increase in the number of adipose cells resulting from overfeeding a newborn for a few weeks after birth. This type of obesity is usually life long.

Systemic Lupus Erythematosus

Systemic lupus erythematosus is an autoimmune connective tissue disease that results in the inflammation in the connective tissue elements of certain organs as well as of tendons and joints. The symptoms depend on the type and number of antibodies present and can be anywhere from mild to severe, and due to the variety of symptoms, lupus may resemble other conditions such as growing pains, arthritis, epilepsy, and even psychologic diseases. The characteristic symptoms include facial and skin rash, sores in the oral cavity, joint pains and inflammation, kidney malfunction, neurologic conditions, anemia, thrombocytopenia, and fluid on the lungs.

GRAPHIC 3-1 Collagen

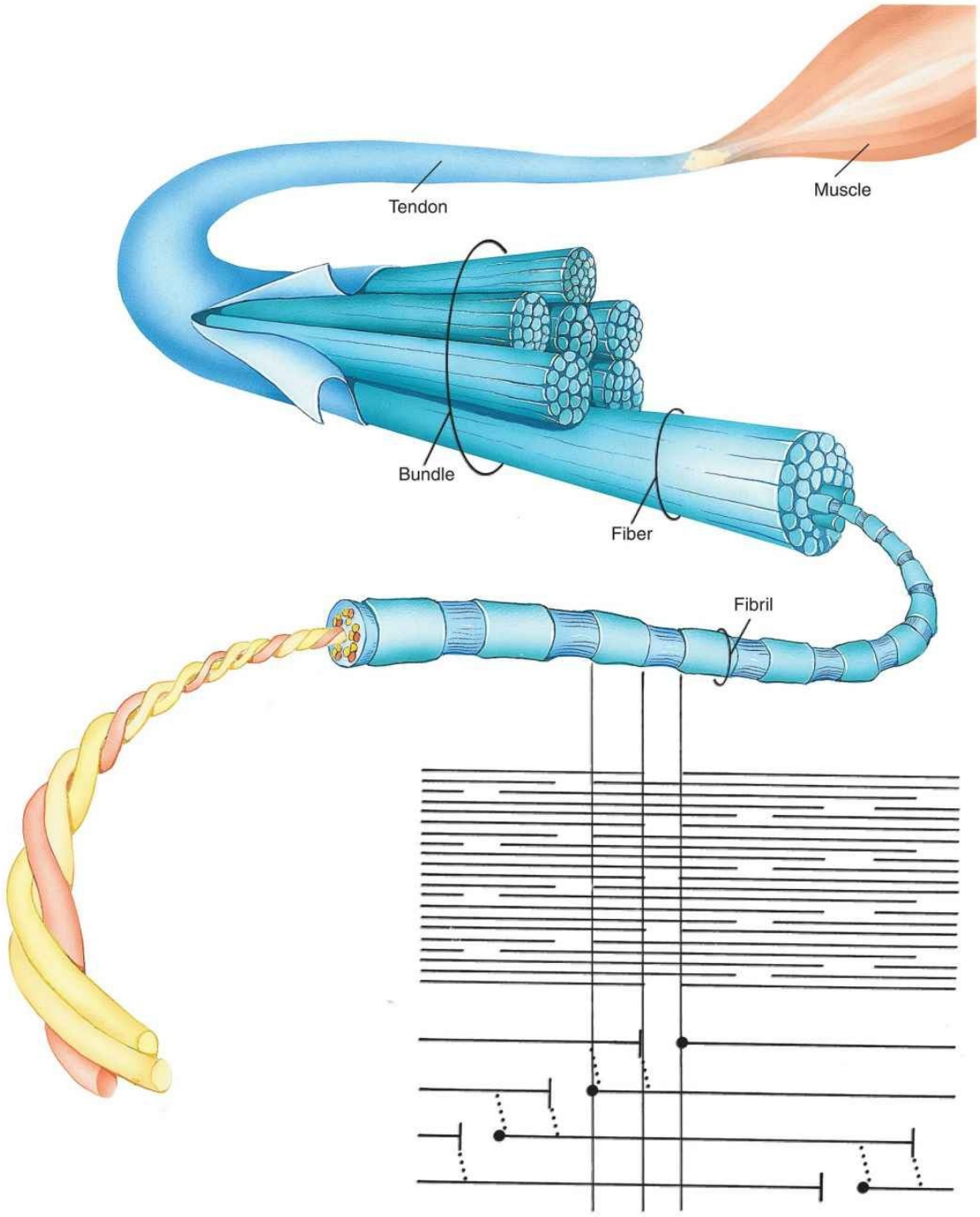

Each collagen fiber bundle is composed of smaller fibrils, which in turn consist of aggregates of **tropocollagen molecules**. Tropocollagen molecules self-assemble in the extracellular environment in such a fashion that there is a gap between the tail of the one and the head of the succeeding molecule of a single row. As fibrils are formed, tails of tropocollagen molecules overlap the heads of tropocollagen molecules in adjacent rows. Additionally, the **gaps** and **overlaps** are arranged so that they are in register with those of neighboring (but not adjacent) rows of tropocollagen molecules. When stained with a heavy metal, such as osmium, the stain preferentially precipitates in the gap regions, resulting in the repeating **light** and **dark** banding of collagen.

GRAPHIC 3-2 Connective Tissue Cells*

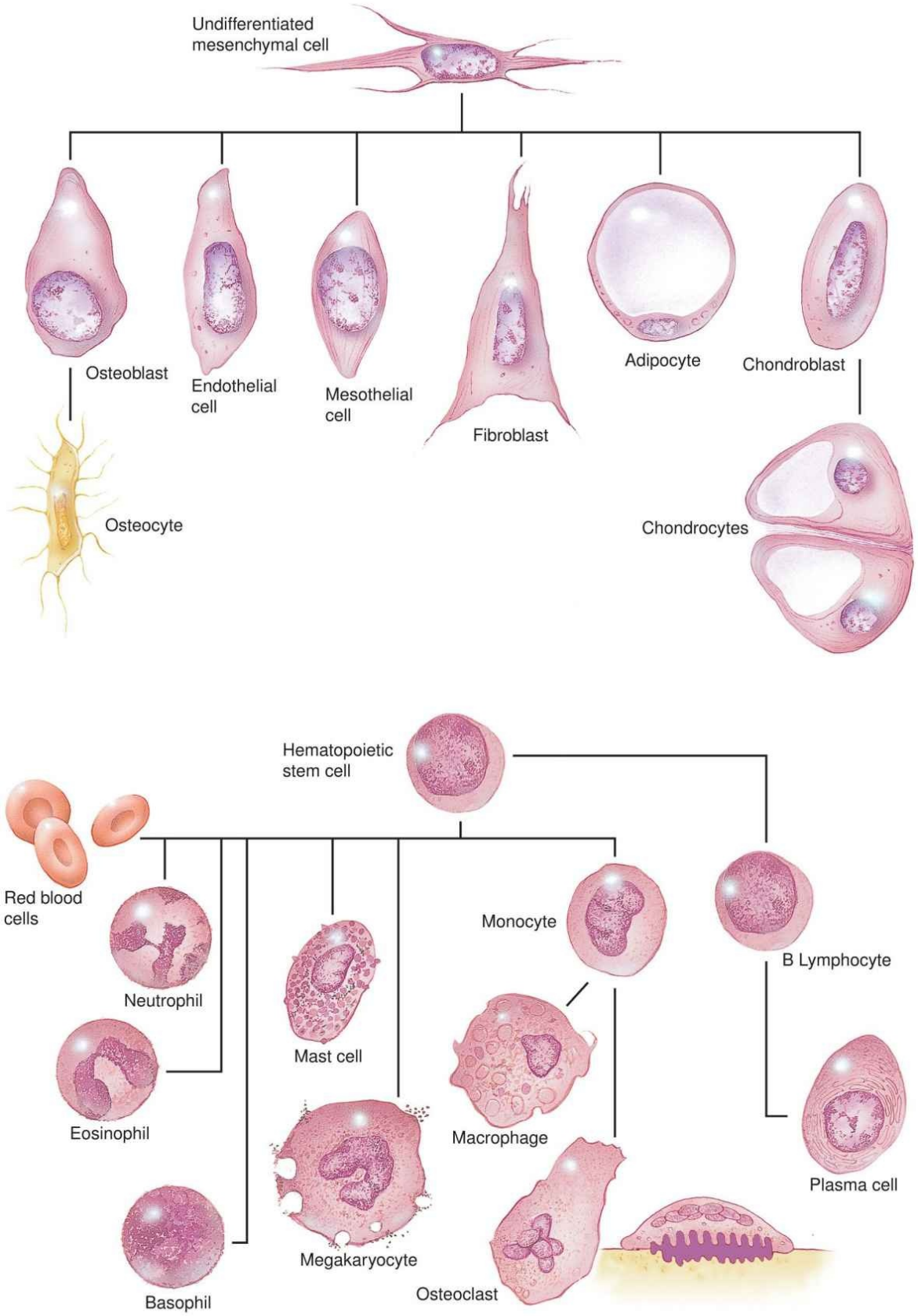

* The cells on this page are not represented in proportion to their actual diameters.

PLATE 3-1 Embryonic and Connective Tissue Proper I

FIGURE 1 Loose (areolar) connective tissue. Paraffin section. ×132.

This photomicrograph depicts a whole mount of mesentery, through its entire thickness. The two large **mast cells** (MC) are easily identified, since they are the largest cells in the field and possess a granular cytoplasm. Although their cytoplasms are not visible, it is still possible to recognize two other cell types due to their nuclear morphology. **Fibroblasts** (F) possess oval nuclei that are paler and larger than the nuclei of **macrophages** (M). The semifluid **ground substance** (GS) through which tissue fluid percolates is invisible, since it was extracted during the preparation of the tissues. However, two types of fibers, the thicker, wavy, ribbon-like, interlacing **collagen fibers** (CF) and the thin, straight, branching **elastic fibers** (EF), are well demonstrated.

FIGURE 2 Mesenchymal connective tissue. Fetal pig. Paraffin section. ×540.

Mesenchymal connective tissue of the fetus is very immature and cellular. The **mesenchymal cells** (MeC) are stellate-shaped to fusiform cells, whose **cytoplasm** (c) can be distinguished from the surrounding matrix. The **nuclei** (N) are pale and centrally located. The ground substance is semifluid in consistency and contains slender reticular fibers. The vascularity of this tissue is evidenced by the presence of **blood vessels** (BV).

FIGURE 3 Mucous connective tissue. Umbilical cord. Human. Paraffin section. ×132.

This example of mucous connective tissue (Wharton's jelly) was derived from the umbilical cord of a fetus. Observe the obvious differences between the two embryonic tissues. The matrix of mesenchymal connective tissue (Fig. 2)

contains no collagenous fibers, whereas this connective tissue displays a loose network of haphazardly arranged **collagen fibers** (CF). The cells are no longer mesenchymal cells; instead, they are **fibroblasts** (F), although morphologically they resemble each other. The empty-looking spaces (*arrows*) are areas where the ground substance was extracted during specimen preparation. *Inset*. **Fibroblast. Umbilical cord. Human. Paraffin section**. ×**270**. Note the centrally placed **nucleus** (N) and the fusiform shape of the **cytoplasm** (c) of this fibroblast.

FIGURE 4 Reticular connective tissue. Silver stain. Paraffin section. ×270.

Silver stain, used in the preparation of this specimen, was deposited on the carbohydrate coating of the **reticular fibers** (RF). Note that these fibers are thin, long, branching structures that ramify throughout the field. Note that in this photomicrograph of a lymph node, the reticular fibers in the lower right-hand corner are oriented in a circular fashion. These form the structural framework of a cortical **lymphatic nodule** (LN). The small round cells are probably **lymphoid cells** (LC), whereas the larger cells, closely associated with the reticular fibers, may be **reticular cells** (RC), although definite identification is not possible with this stain. It should be noted that reticular connective tissue is characteristically associated with lymphatic tissue.

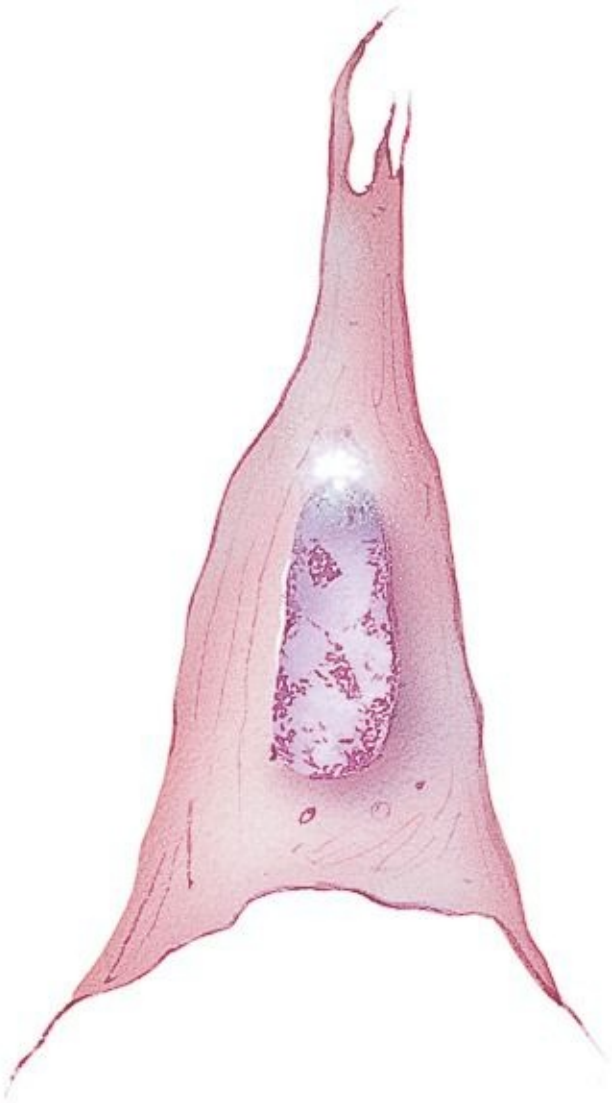

Fibroblast

KEY					
BV	blood vessel	**GS**	ground substance	**MeC**	mesenchymal cell
C	cytoplasm	**LC**	lymphoid cell	**N**	nucleus
CF	collagen fiber	**LN**	lymphatic nodule	**RC**	reticular cell
EF	elastic fiber	**M**	macrophage	**RF**	reticular fiber
F	fibroblast	**MC**	mast cell		

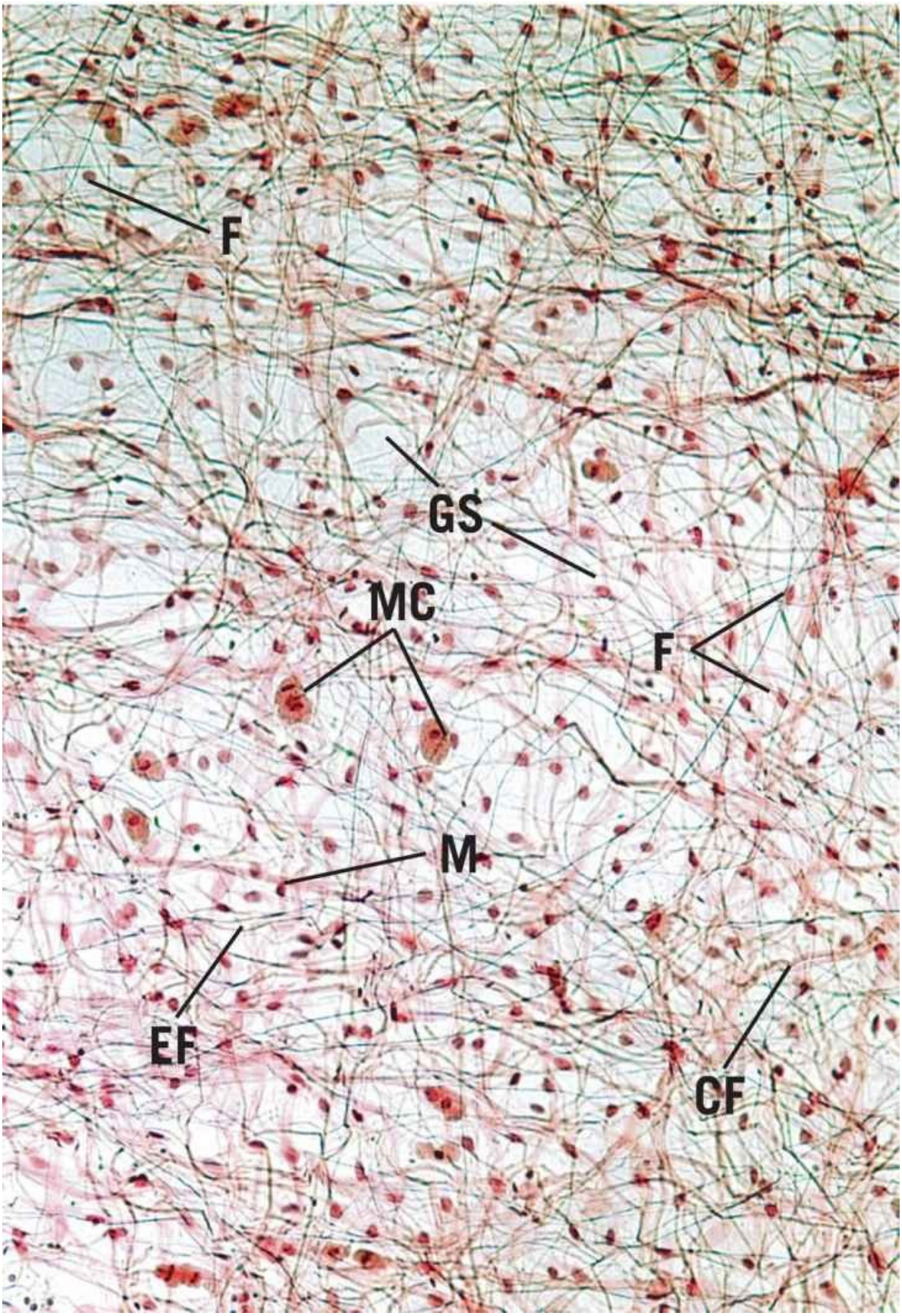
F
GS
MC
F
M
EF
CF

FIGURE 1

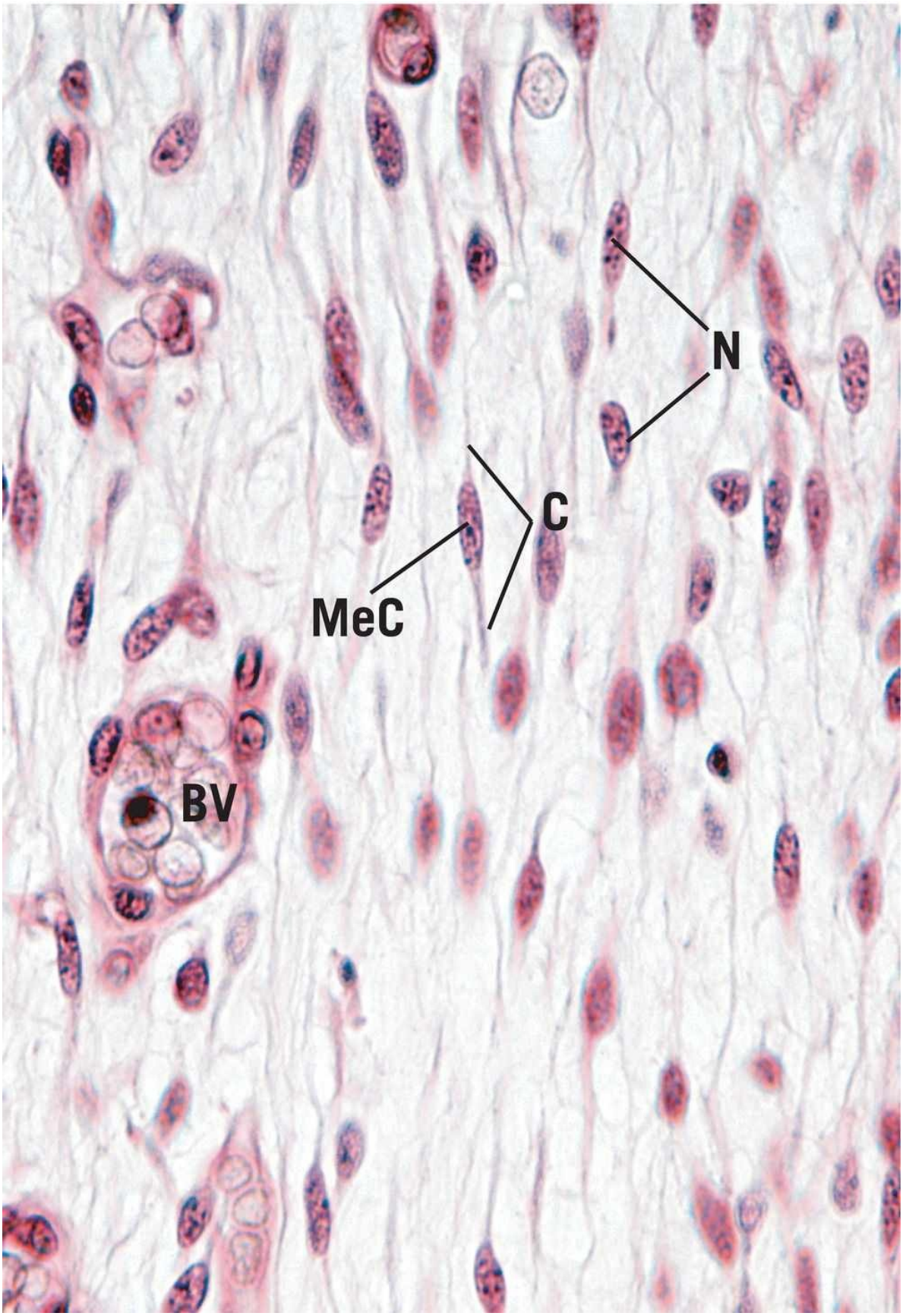
N
C
MeC
BV

FIGURE 2

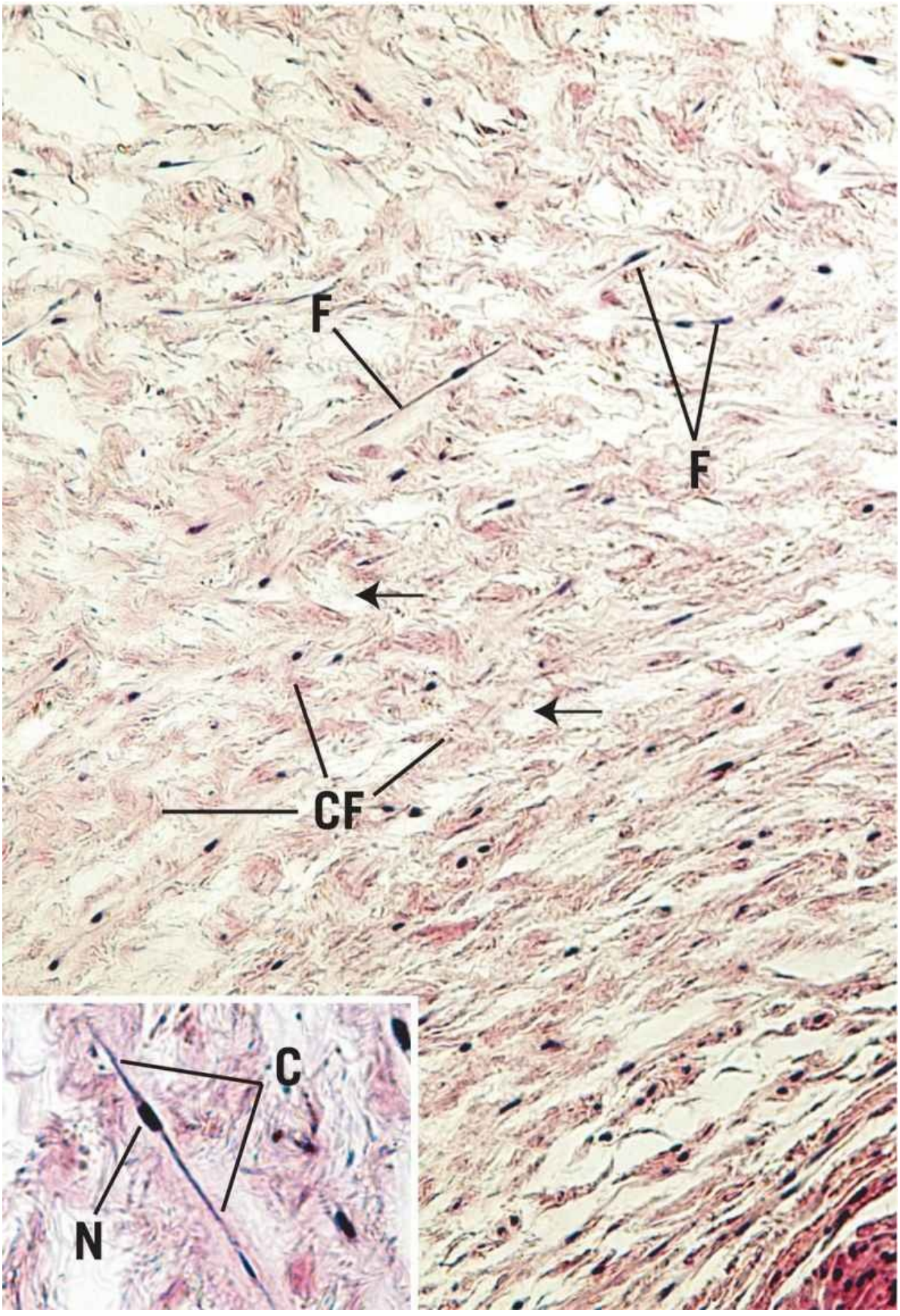
F
F
CF
C
N

FIGURE 3

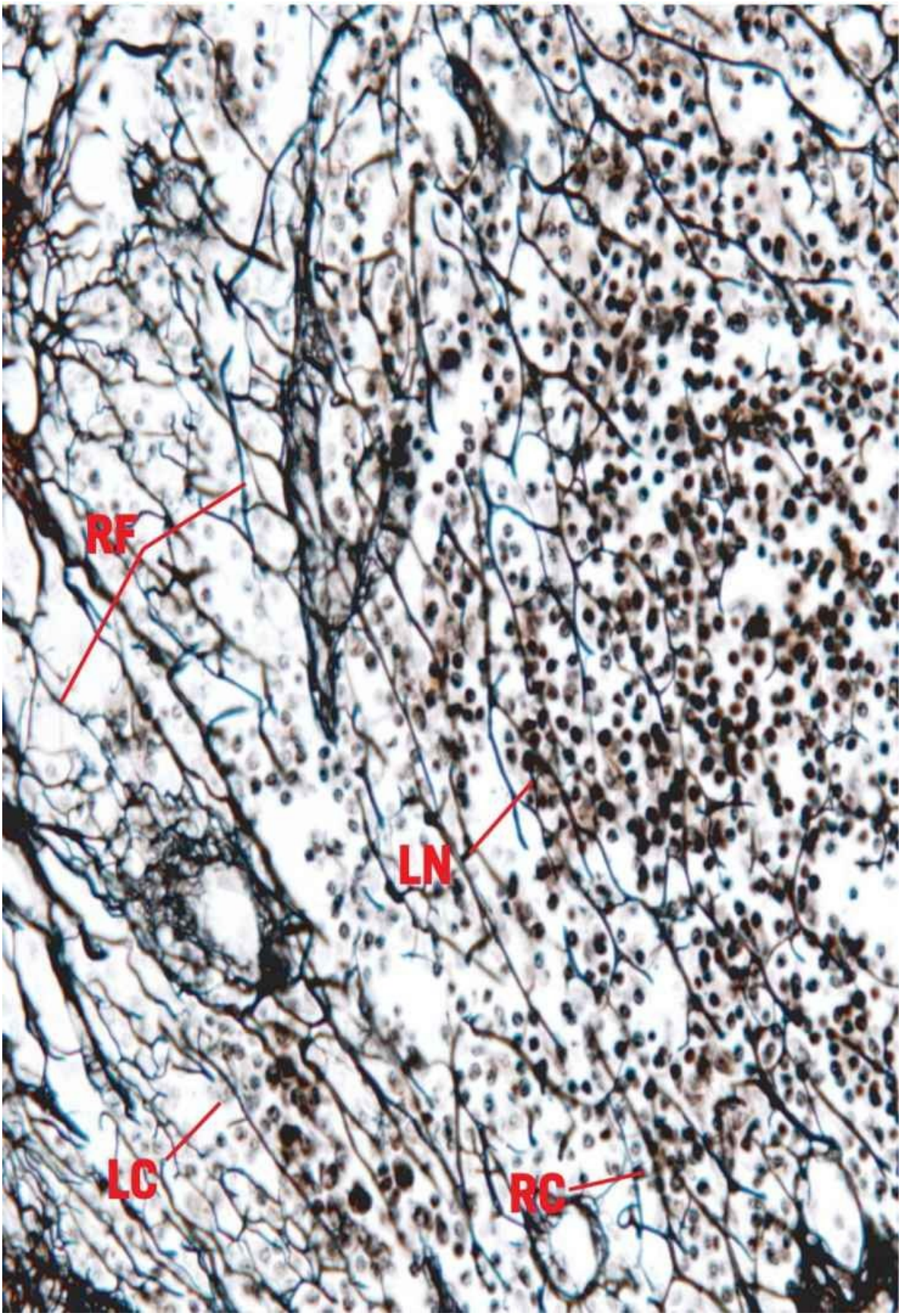
RF
LN
LC
RC

FIGURE 4

PLATE 3-2 Connective Tissue Proper II

FIGURE 1 Adipose tissue. Hypodermis. Monkey. Plastic section. ×132.

This photomicrograph of adipose tissue is from monkey hypodermis. The **adipocytes** (A), or fat cells, appear empty due to tissue processing that dissolves fatty material. The **cytoplasm** (c) of these cells appears as a peripheral rim, and the **nucleus** (N) is also pressed to the side by the single, large **fat droplet** (FD) within the cytoplasm. Fat is subdivided into lobules by **septa** (S) of connective tissue conducting **vascular elements** (BV) to the adipocytes. Fibroblast nuclei (*arrows*) are clearly evident in the connective tissue septa. Note the presence of the secretory portions of a **sweat gland** (SG) in the upper aspect of this photomicrograph.

FIGURE 2 Dense irregular collagenous connective tissue. Palmar skin. Monkey. Plastic section. ×132.

The dermis of the skin provides a good representation of dense irregular collagenous connective tissue. The thick, coarse, intertwined bundles of **collagen fibers** (CF) are arranged in a haphazard fashion. Although this tissue has numerous **blood vessels** (BV) and **nerve fibers** (NF) branching through it, it is not a very vascular tissue. Dense irregular connective tissue is only sparsely supplied with cells, mostly fibroblasts and macrophages, whose **nuclei** (N) appear as dark dots scattered throughout the field. At this magnification, it is not possible to identify the cell types with any degree of accuracy. The large epithelial structure in the upper center of the field is the **duct** (d) of a sweat gland. At higher magnification (*Inset*, ×540), the coarse bundles of collagen fibers are composed of a conglomeration of **collagen fibrils** (Cf) intertwined around each other. The three cells, whose **nuclei** (N) are clearly evident, cannot be identified with any degree of certainty, even though the **cytoplasm** (c) of the two on the left-hand side is visible. It is possible that they are macrophages, but

without employing special staining techniques, the possibility of their being fibroblasts cannot be ruled out.

FIGURE 3 Dense regular collagenous connective tissue. l.s. Tendon. Monkey. Plastic section. ×270.

Tendons and ligaments present the most vivid examples of dense regular collagenous connective tissue. This connective tissue type is composed of regularly oriented parallel **bundles of collagen fibers** (CF), where individual bundles are demarcated by parallel rows of **fibroblasts** (F). Nuclei of these cells are clearly evident as thin, dark lines, whereas their **cytoplasm** (c) is only somewhat discernible. With hematoxylin and eosin, the collagen bundles stain a more or less light shade of pink with parallel rows of dark blue nuclei of fibroblasts interspersed among them.

FIGURE 4 Dense regular collagenous connective tissue. x.s. Tendon. Paraffin section. ×270.

Transverse sections of tendon present a typical appearance. Tendon is organized into fascicles that are separated from each other by the **peritendineum** (P) surrounding each fascicle. **Blood vessels** (BV) may be observed in the peritendineum. Collagen bundles within the fascicles are regularly arranged; however, shrinkage due to preparation causes an artifactual layering (*arrows*), although in some preparations swelling of the tissue results in a homogenous appearance. The nuclei of **fibroblasts** (F) appear to be strewn about in a haphazard manner.

Adipocyte

KEY

A	adipocyte	**d**	duct	**P**	peritendineum
BV	blood vessel	**F**	fibroblast	**S**	septum
C	cytoplasm	**FD**	fat droplet	**SG**	sweat gland
Cf	collagen fibril	**N**	nucleus		
CF	bundle of collagen fibers	**NF**	nerve fiber		

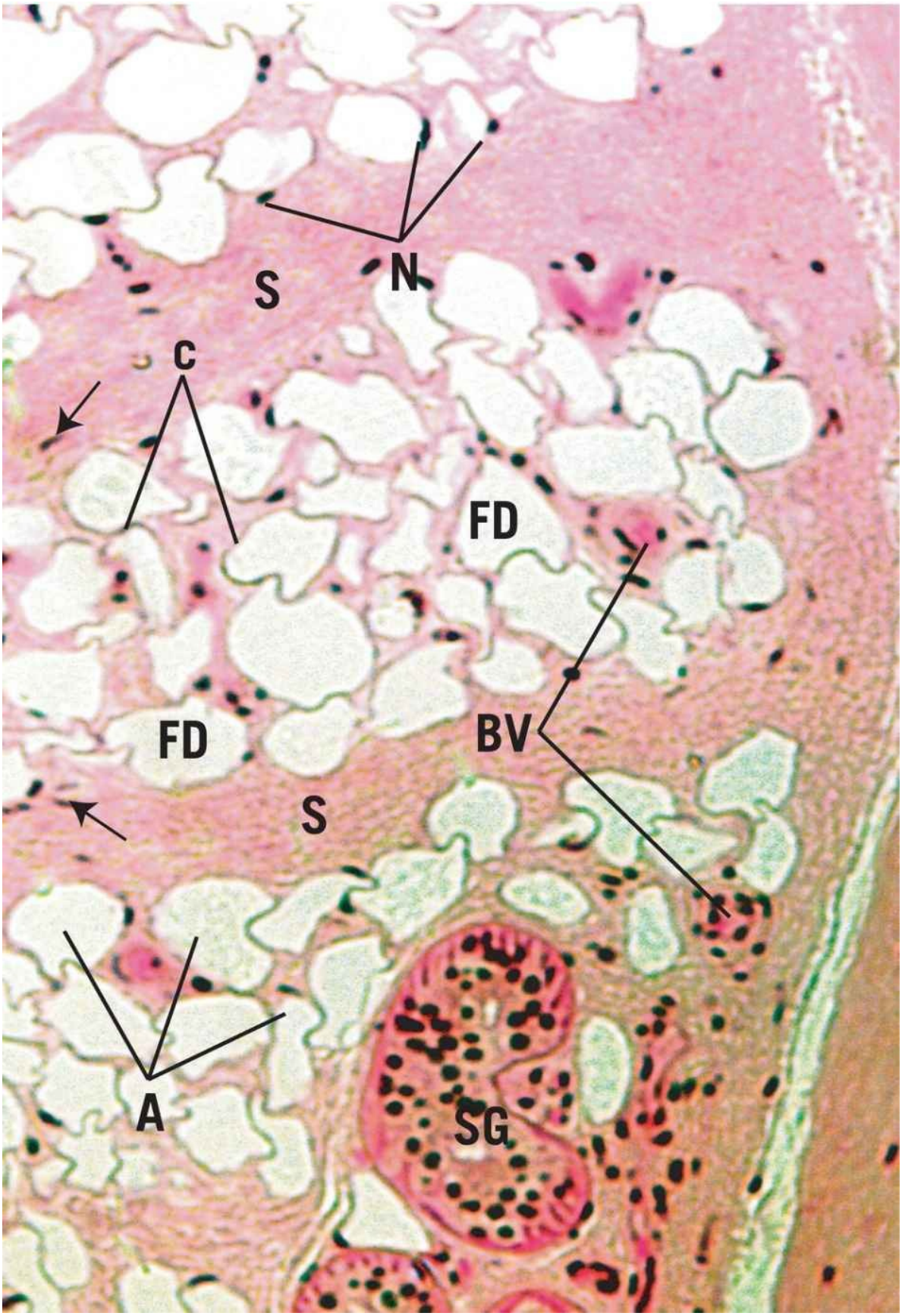
N
S
C
FD
FD
BV
S
A
SG

FIGURE 1

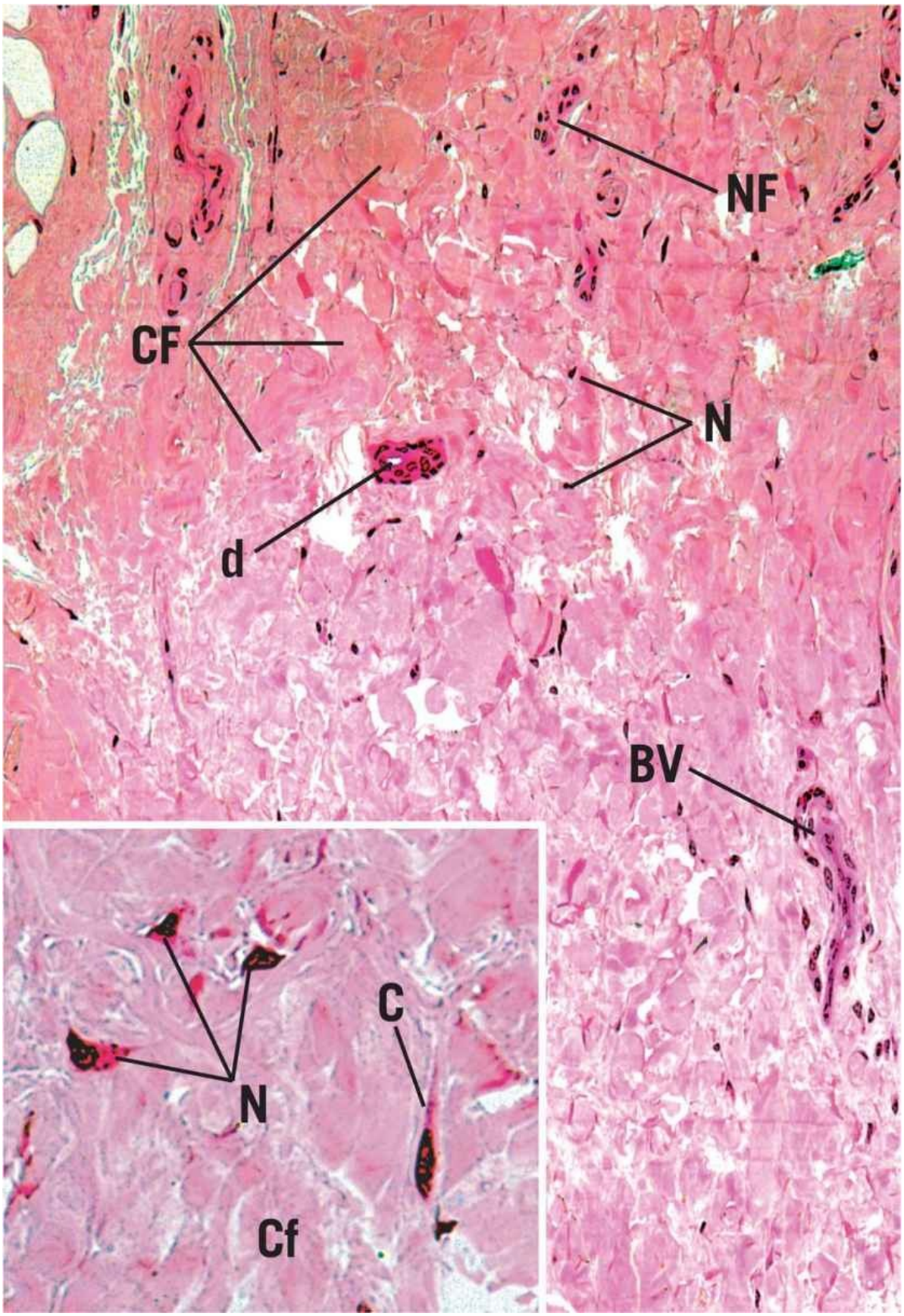
NF
CF
N
d
BV
C
N
Cf

FIGURE 2

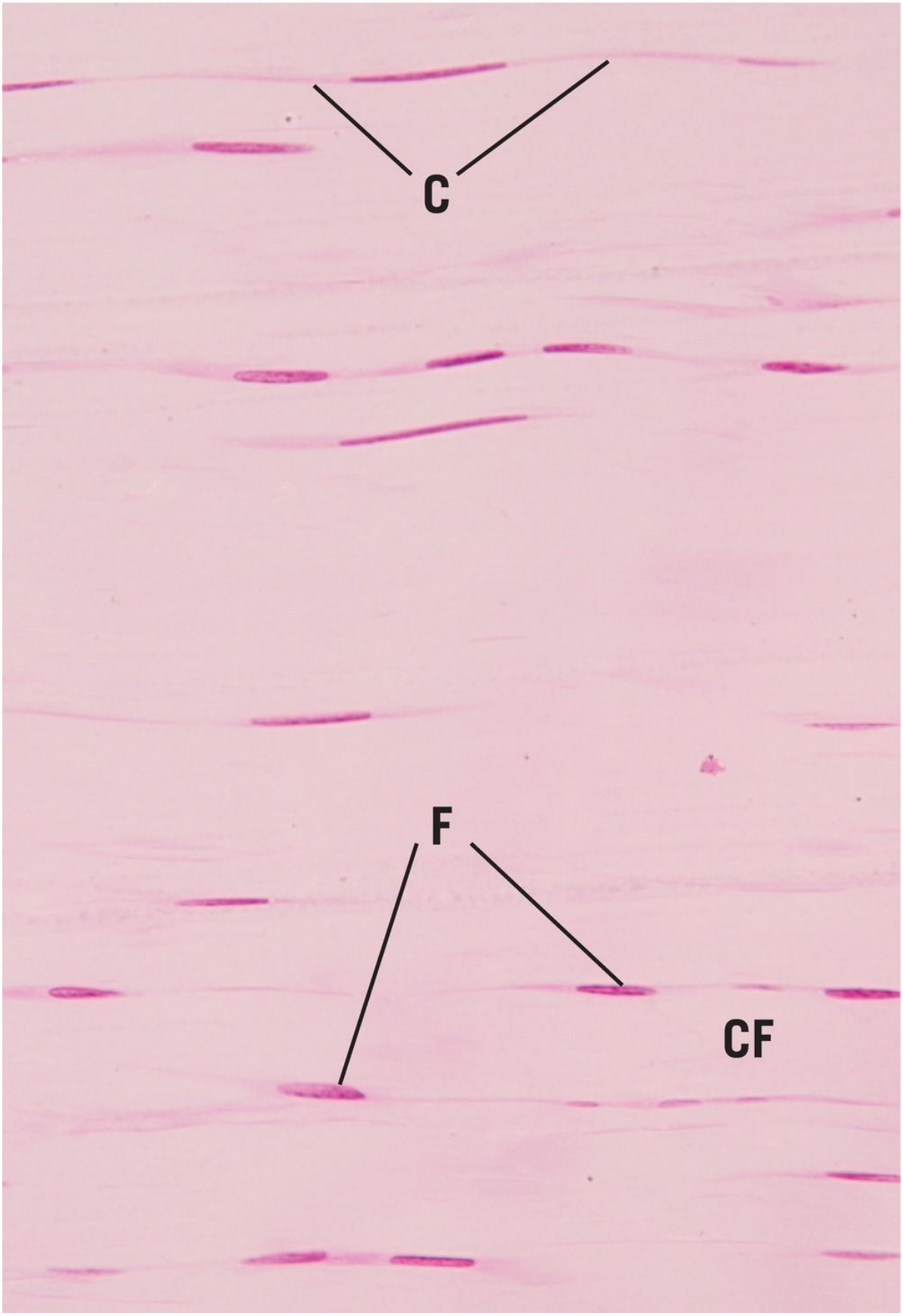
C
F
CF

FIGURE 3

F
P
BV

FIGURE 4

PLATE 3-3 Connective Tissue Proper III

FIGURE 1 Dense regular elastic connective tissue. l.s. Paraffin section. ×132.

This longitudinal section of dense regular elastic tissue demonstrates that the **elastic fibers** (EF) are arranged in parallel arrays. However, the fibers are short and are curled at their ends (*arrows*). The white spaces among the fibers represent the loose connective tissue elements that remain unstained. The cellular elements are composed of parallel rows of flattened fibroblasts. These cells are also unstained and cannot be distinguished in this preparation.

FIGURE 2 Dense regular elastic connective tissue. x.s. Paraffin section. ×132.

A transverse section of dense regular elastic connective tissue displays a characteristic appearance. In some areas, the fibers present precise cross-sectional profiles as dark dots of various diameters (*arrows*). Other areas present oblique sections of these fibers, represented by short linear profiles (*arrowhead*). As in the previous figure, the white spaces represent the unstained loose connective tissue elements. The large clear area (*middle left*) is also composed of loose connective tissue surrounding **blood vessels** (BV).

FIGURE 3 Elastic laminae (membranes). Aorta. Paraffin section. ×132.

The wall of the aorta is composed of thick, concentrically arranged **elastic membranes** (EM). Since these sheet-like membranes wrap around within the wall of the aorta, in transverse sections, they present discontinuous, concentric circles, which in this photomicrograph are represented by more or less parallel, wavy, dark lines (*arrows*). The connective tissue material between membranes is

composed of ground substance, **collagen fibers** (CF), and reticular fibers. Also present are fibroblasts and smooth muscle cells, whose nuclei may be discerned.

FIGURE 4 Mast cells, plasma cells, macrophages.

Mast cells (MC) are conspicuous components of connective tissue proper, **Figure 4a** (Tendon. Monkey. Plastic section. ×540), although they are only infrequently encountered. Note the round to oval nucleus and numerous small granules in the cytoplasm. Observe also, among the bundles of **collagen fibers** (CF), the nuclei of several fibroblasts. Mast cells are very common components of the subepithelial connective tissue (lamina propria) of the digestive tract, **Figure 4b** (Jejunum. Monkey. Plastic section. ×540). Note the **basement membrane** (BM) separating the connective tissue from the **simple columnar epithelium** (E), whose nuclei are oval in shape. The denser, more amorphous nuclei (*arrows*) belong to lymphoid cells, migrating from the connective tissue into the intestinal lumen. The lamina propria also houses numerous **plasma cells** (PC), as evidenced in **Figure 4c** (Jejunum. Monkey. Plastic section. ×540). Plasma cells are characterized by clockface ("cartwheel") nuclei, as well as by a clear paranuclear Golgi zone (*arrowhead*). **Figure 4d** (Macrophage. Liver, injected. Paraffin section. ×270) is a photomicrograph of the liver that was injected with India ink. This material is preferentially phagocytosed by macrophages of the liver, known as **Kupffer cells** (KC). These cells appear as dense, black structures in the liver sinusoids; vascular channels are represented by clear areas (*arrow*). An individual Kupffer cell (*Inset*. Paraffin section. ×540) displays the **nucleus** (N) as well as the granules of India ink (*arrowhead*) in its cytoplasm.

Plasma cell

KEY					
BM	basement membrane	**EF**	elastic fiber	**KC**	Kupffer cell
BV	blood vessel	**EM**	elastic membrane	**N**	nucleus
CF	collagen fiber	**MC**	mast cell	**PC**	plasma cell

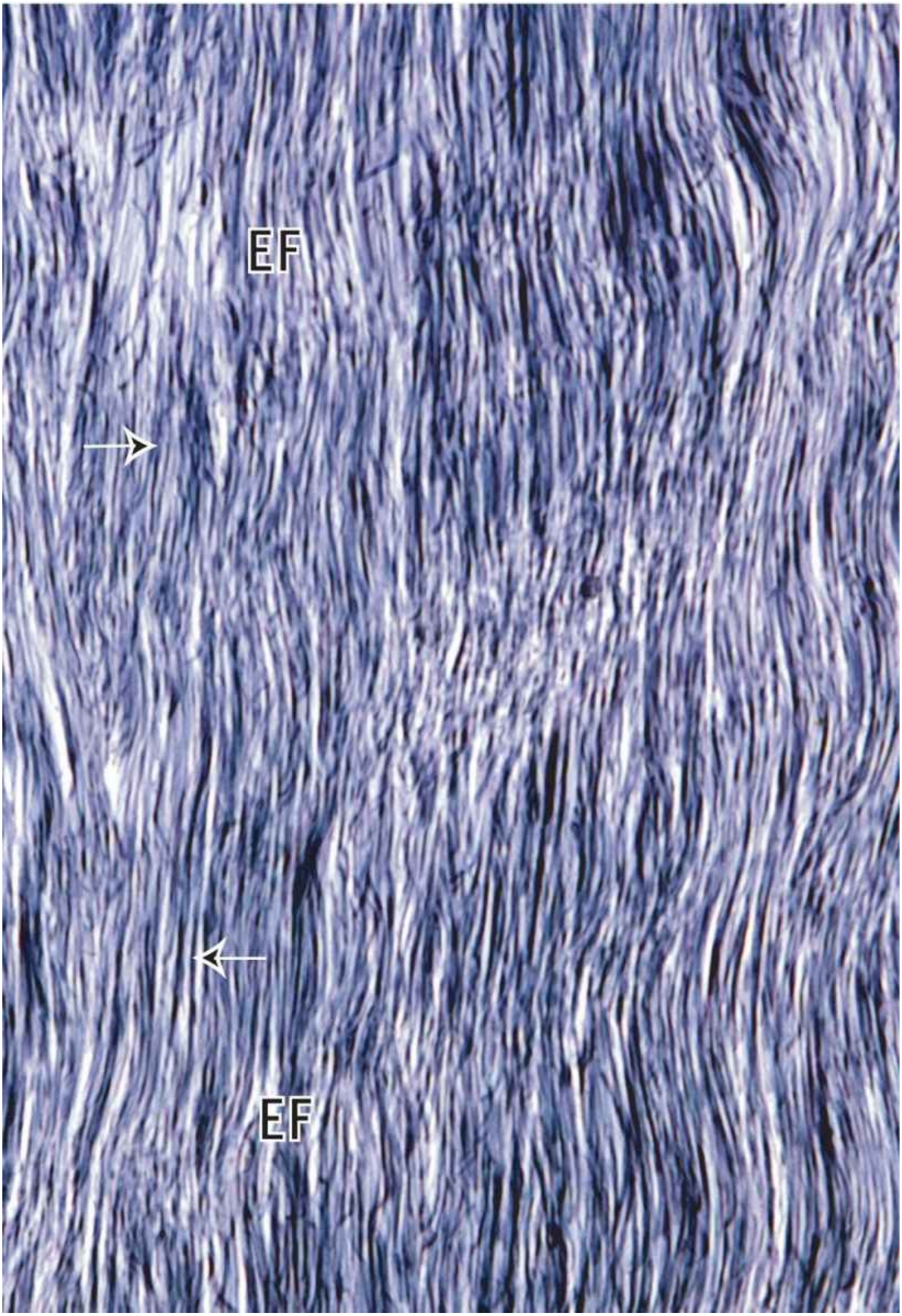
EF
EF

FIGURE 1

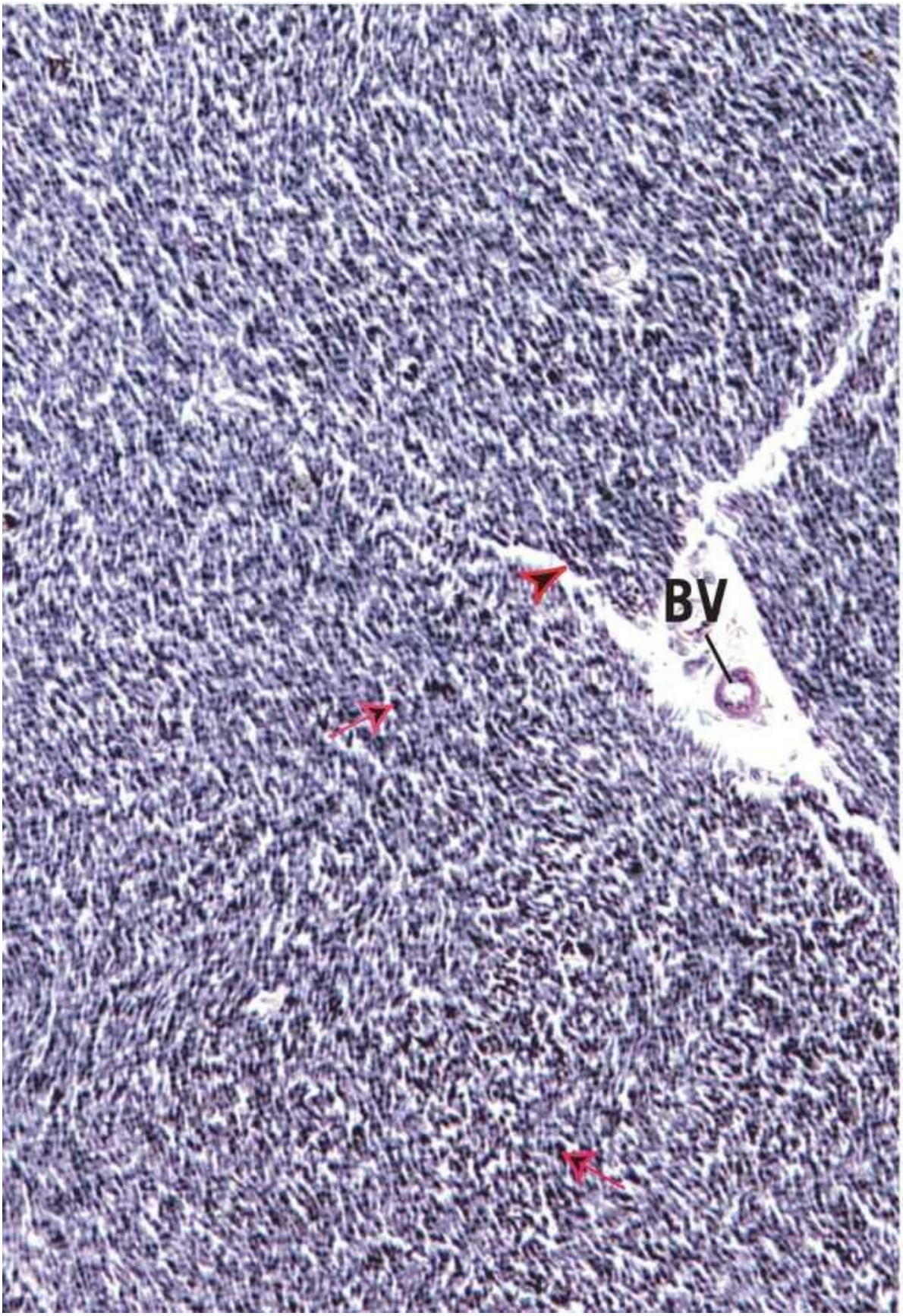
BV

FIGURE 2

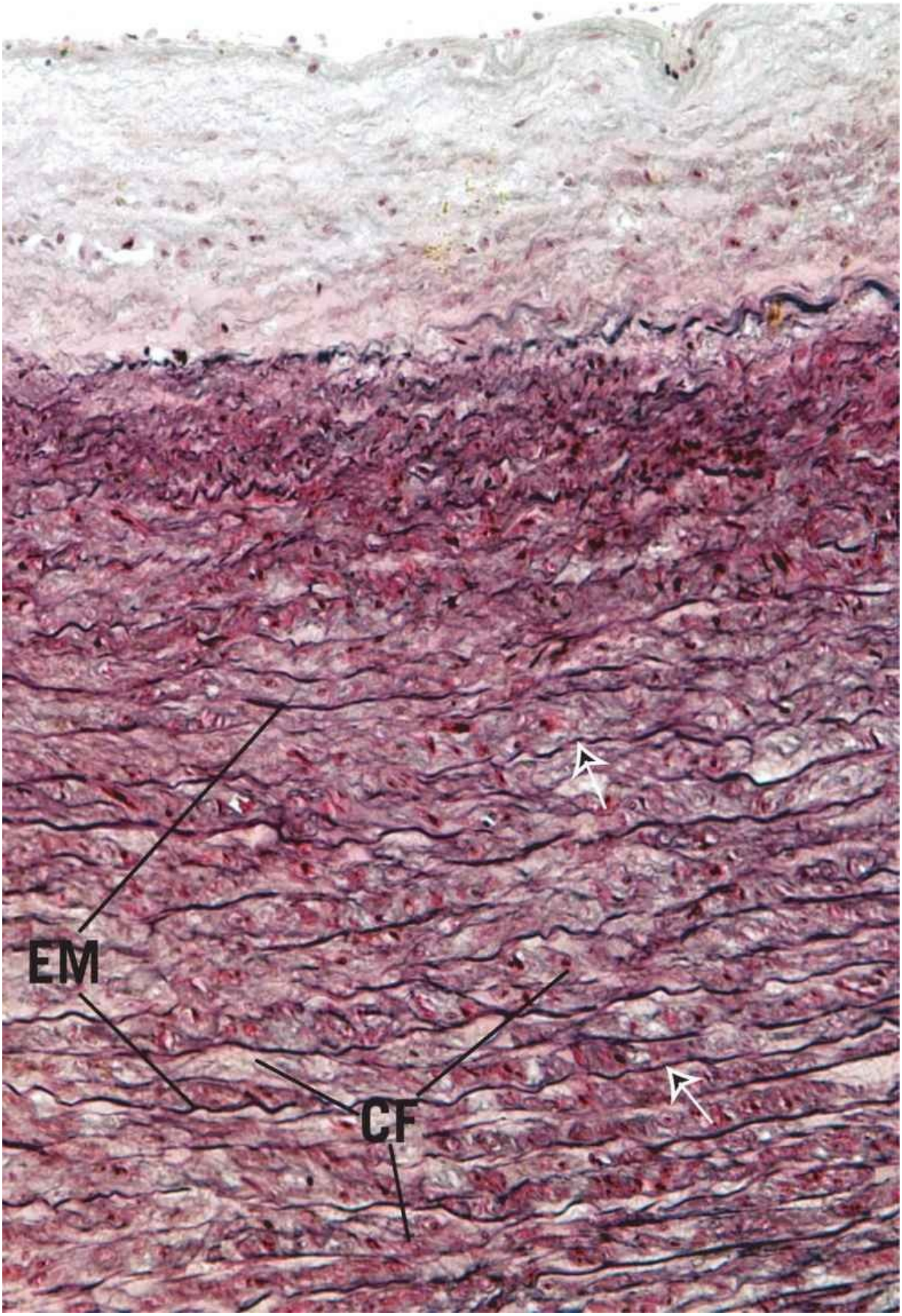
EM
CF

FIGURE 3

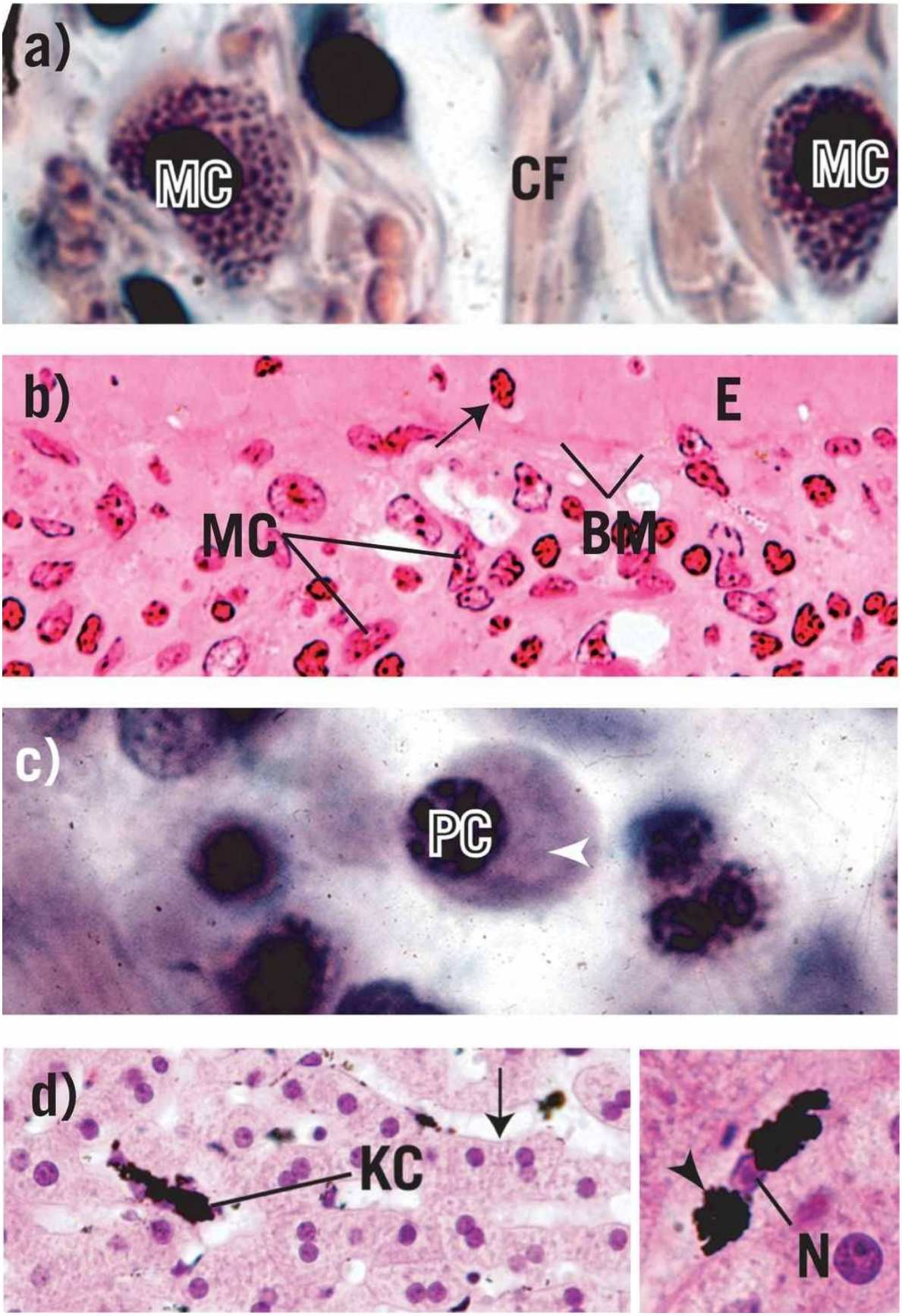
a)
MC
CF
MC
b)
E
MC
BM
c)
PC
d)
KC
N

FIGURE 4

PLATE 3-4 Fibroblasts and Collagen, Electron Microscopy

N
G
F
Cf**
p
m
rER
p
Cf*
F
N

FIGURE 1

FIGURE 1 Fibroblast. Baboon. Electron microscopy. ×11,070.

This electron micrograph of **fibroblasts** (F) demonstrates that they are long, fusiform cells whose **processes** (p) extend into the surrounding area, between bundles of collagen fibrils. These cells manufacture collagen, reticular and elastic fibers, and the ground substance of connective tissue. Therefore, they are rich in organelles, such as **Golgi apparatus** (G), **rough endoplasmic reticulum** (rER), and **mitochondria** (m); however, in the quiescent stage, as in tendons, where they no longer actively synthesize the intercellular elements of connective tissue, the organelle population of fibroblasts is reduced in number, and the plump, euchromatic **nucleus** (N) becomes flattened and heterochromatic. Note that the bundles of **collagen fibrils** (Cf) are sectioned both transversely (*asterisk*) and longitudinally (*double asterisks*). Individual fibrils display alternating transverse dark and light banding (*arrows*) along their length. The specific banding results from the ordered arrangement of the tropocollagen molecules constituting the collagen fibrils. (From Simpson D, Avery B. Pathologically altered fibroblasts within lymphoid cell infiltrates in early gingivitis. J Periodontol 1974;45:500–510.)

PLATE 3-5 Mast Cell, Electron Microscopy

p
m
Gr
m
N
G

FIGURE 1

FIGURE 1 Mast cell. Rat. Electron microscopy. ×14,400.

This electron micrograph of a rat peritoneal mast cell displays characteristics of this cell. Note that the **nucleus** (N) is not lobulated, and the cell contains organelles, such as **mitochondria** (m) and **Golgi apparatus** (G). Numerous **processes** (p) extend from the cell. Observe that the most characteristic component of this cell is that it is filled with numerous membrane-bound **granules** (Gr) of more or less uniform density. These granules contain heparin, histamine, and serotonin (although human mast cells do not contain serotonin). Additionally, mast cells release a number of unstored substances that act in allergic reactions. (From Lagunoff D. Contributions of electron microscopy to the study of mast cells. J Invest Dermatol 1972;58:296–311.)

PLATE 3-6 Mast Cell Degranulation, Electron Microscopy

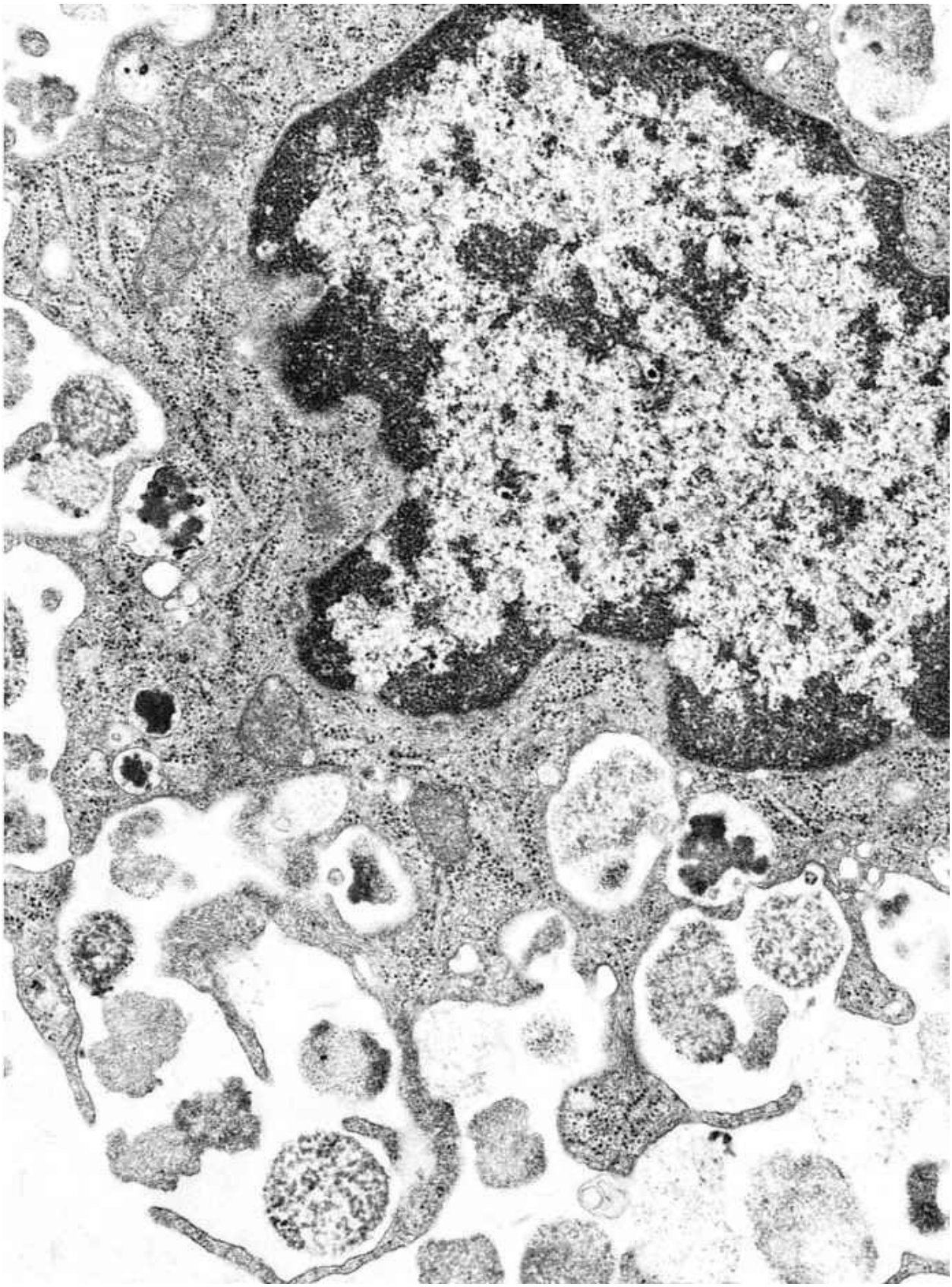

FIGURE 1

FIGURE 1 Mast cell degranulation. Rat. Electron microscopy. ×20,250.

Mast cells possess receptor molecules on their plasma membrane, which are specific for the constant region of IgE antibody molecules. These molecules attach to the mast cell surface and, as the cell comes in contact with those specific antigens to which it was sensitized, the antigen binds with the active regions of the IgE antibody. Such antibody-antigen binding on the mast cell surface causes degranulation, that is, the release of granules, as well as the release of the unstored substances that act in allergic reactions. Degranulation occurs very quickly but requires both ATP and calcium. Granules at the periphery of the cell are released by fusion with the cell membrane, whereas granules deeper in the cytoplasm fuse with each other, forming convoluted intracellular canaliculi that connect to the extracellular space. Such a canaliculus may be noted in the bottom left-hand corner of this electron micrograph. (From Lagunoff D. Contributions of electron microscopy to the study of mast cells. J Invest Dermatol 1972;58:296–311.)

PLATE 3-7 Developing Fat Cell, Electron Microscopy

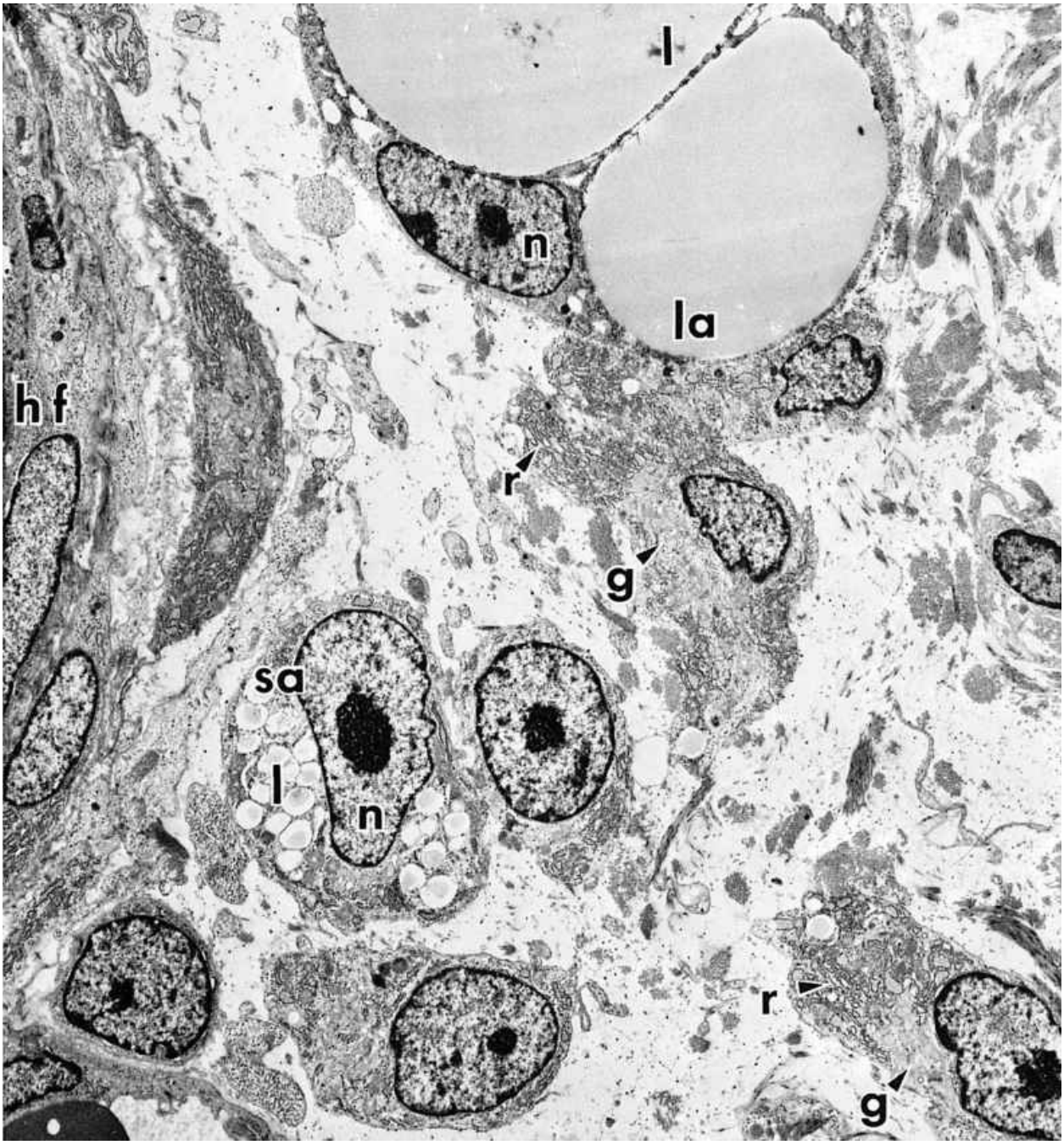

FIGURE 1

FIGURE 1 Developing fat cell. Rat. Electron microscopy. ×3,060.

This electron micrograph from the developing rat hypodermis displays a region of the developing **hair follicle** (hf). The peripheral aspect of the hair follicle

presents a **small adipocyte** (sa) whose **nucleus** (n) and nucleolus are clearly visible. Although white adipose cells are unilocular, in that the cytoplasm of the cell contains a single, large droplet of lipid, during development lipid begins to accumulate as small **droplets** (l) in the cytoplasm of the small adipocyte. As the fat cell matures to become a **large adipocyte** (la), its **nucleus** (n) is displaced peripherally, and the lipid **droplets** (l) fuse to form several large droplets, which will eventually coalesce to form a single, central fat deposit. The nucleus displays some alterations during the transformation from small to large adipocytes, in that the nucleolus becomes smaller and less prominent. Immature adipocytes are distinguishable, since they possess a well-developed **Golgi apparatus** (g) that is actively functioning in the biosynthesis of lipids. Moreover, the **rough endoplasmic reticulum** (r) presents dilated cisternae, indicative of protein synthetic activity. Note the capillary, whose lumen displays a red blood cell in the lower left-hand corner of this photomicrograph. (From Hausman G, Campion D, Richardson R, Martin R. Adipocyte development in the rat hypodermis. Am J Anat 1981;161:85–100.)

Selected Review of Histologic Images

REVIEW PLATE 3-1

FIGURE 1 Loose (areolar) connective tissue. Paraffin section. ×540.

Note that in loose (areolar) connective tissue, generally three types of cells are evident. It is easy to differentiate between the oval, paler, and larger nuclei of **fibroblasts** (F) from the smaller and denser nuclei of **macrophages** (M). The large **mast cells** (MC) are clearly evident and their granular cytoplasm is relatively easy to note. The **collagen fibers** (CF) of loose connective tissue are thicker than the **elastic fibers** (EF). The empty-appearing background is filled with **ground substance** (GS) in the living tissue.

FIGURE 2 Mucous connective tissue. Umbilical cord. Human. Paraffin section. ×540.

This photomicrograph is a high magnification of mucous connective tissue derived from the umbilical cord. Note that, in section, the **fibroblast** (F) appears as an elongated, spindle-shaped cell with a more or less rectangular-shaped **nucleus** (N) and very little **cytoplasm** (C) filling the narrow cell. Observe the clumps of **collagen fiber** (CF) bundles and the empty-appearing spaces that are filled with **ground substance** (GS) in the living tissue.

FIGURE 3 Reticular connective tissue. Silver stain. Human. Paraffin section. ×132.

This specimen was stained with silver to demonstrate the thin **reticular fibers** (RF) composed of type III collagen fibers that form the basic architecture of the spleen and lymph nodes. The circular outline of the **lymphoid nodule** (LN) is clearly evident as are the **nuclei** (N) of lymphocytes that occupy much of this organ.

FIGURE 4 Adipose tissue. Human. Paraffin section. ×270.

This photograph of adipose tissue is from the fat deposit that surrounds the human suprarenal gland. The **adipocytes** (A), or fat cells, appear empty due to tissue processing that dissolves fatty material. The **cytoplasm** (C) of these cells is pushed to the periphery, and the **nucleus** (N) is also pressed to the periphery by the single, large **fat droplet** (FD) that occupies most of the space within the cytoplasm. Adipose tissue is subdivided into lobes and lobules by connective tissue septa that carry **blood vessels** (BV) to the adipocytes.

KEY

A	adipocyte	**F**	fibroblast	**MC**	mast cell
BV	blood vessel	**FD**	fat droplet	**N**	nucleus
C	cytoplasm	**GS**	ground substance	**RF**	reticular fiber
CF	collagen fiber	**LN**	lymphoid nodule		
EF	elastic fiber	**M**	macrophage		

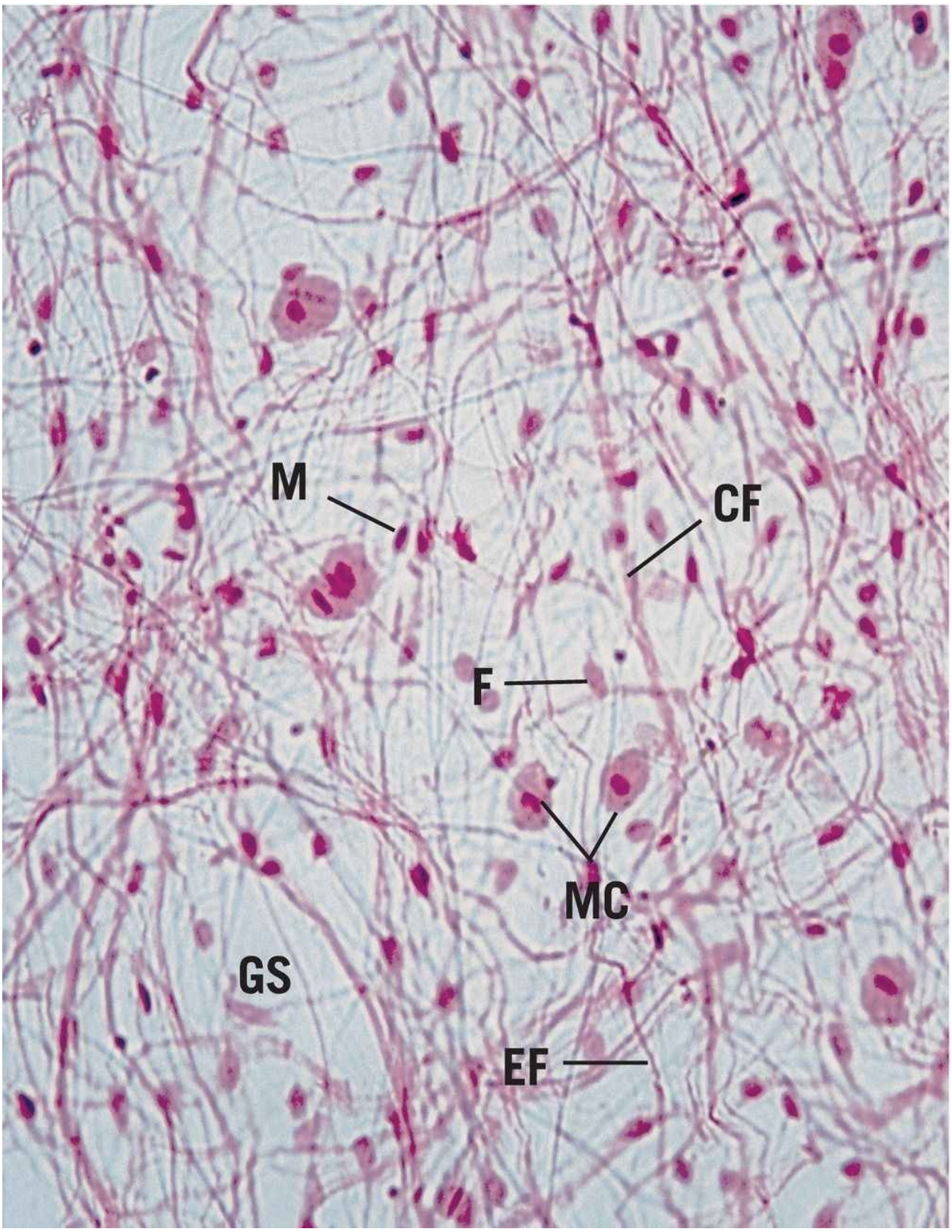

FIGURE 1

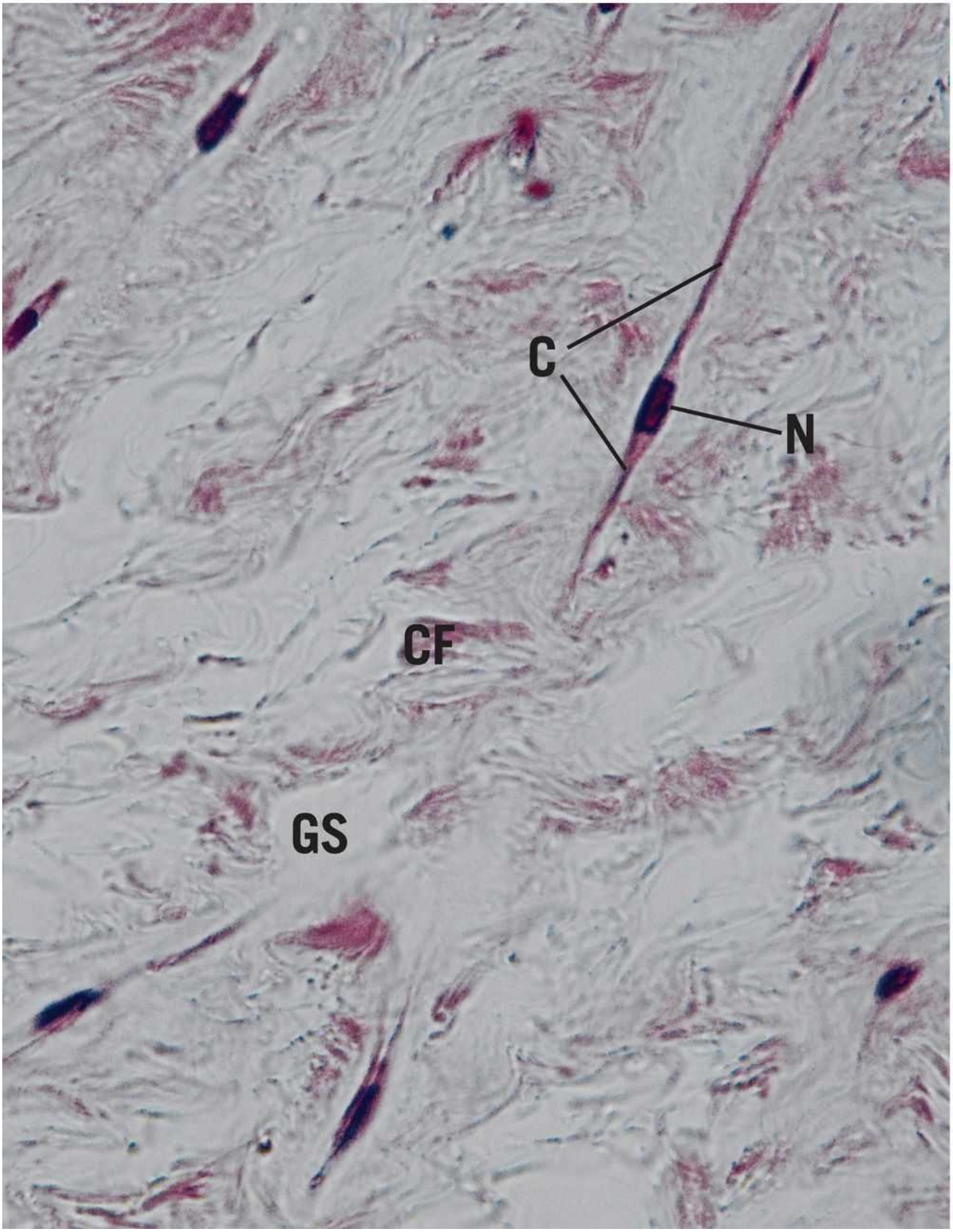

FIGURE 2

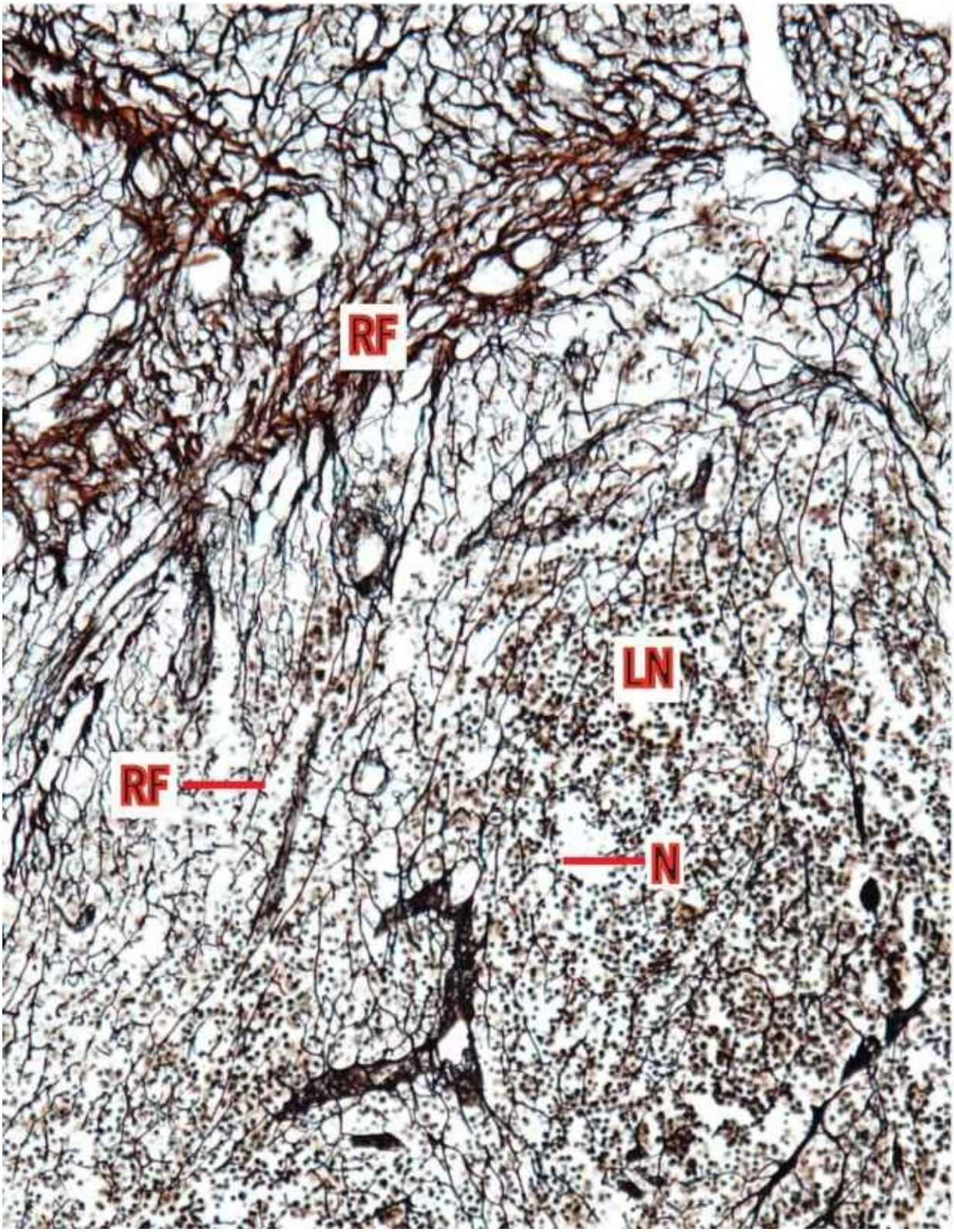

FIGURE 3

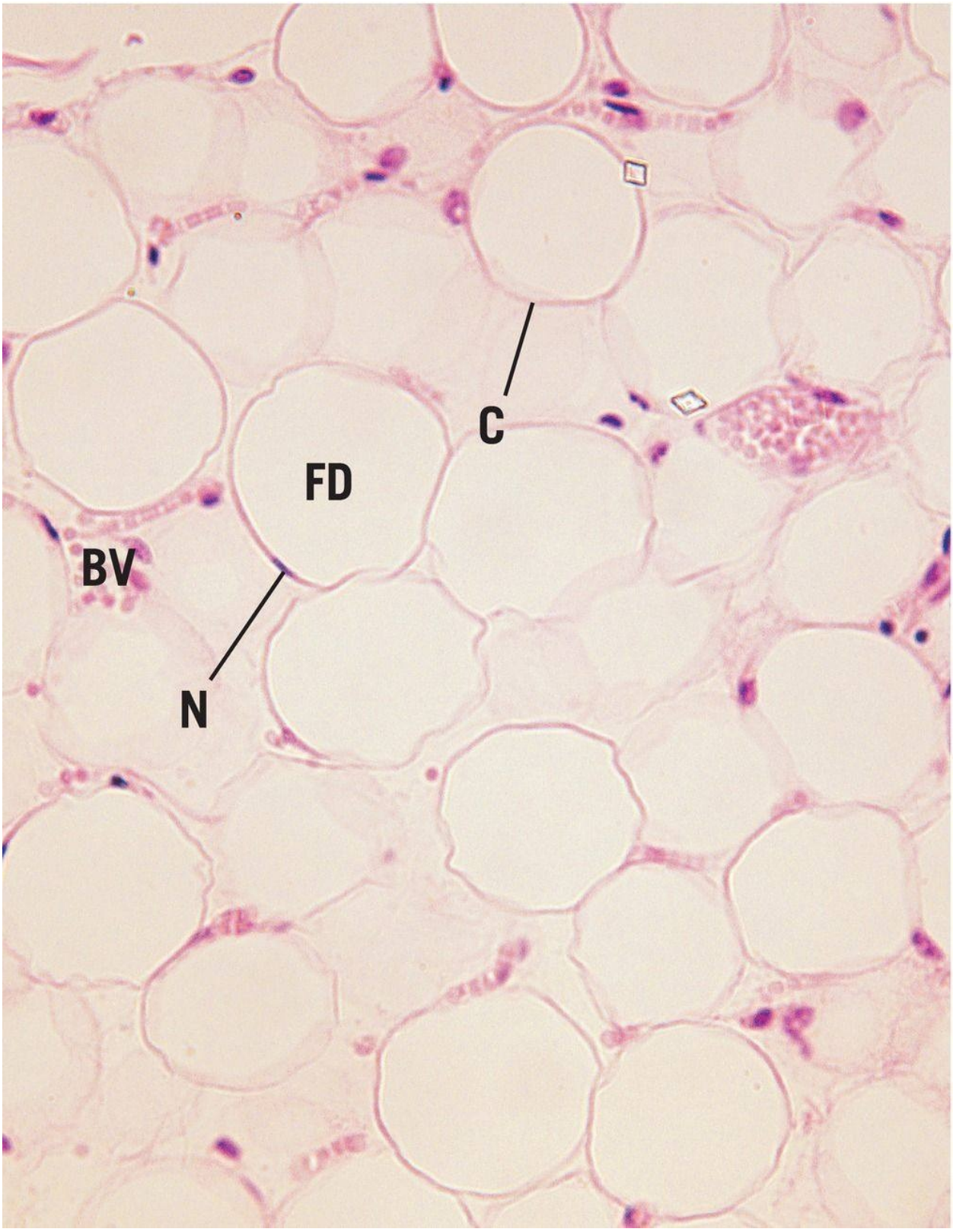

FIGURE 4

REVIEW PLATE 3-2

FIGURE 1 Dense regular collagenous connective tissue. Tendon. Human. Paraffin section. ×540.

Tendons and ligaments present the most vivid examples of dense regular collagenous connective tissue. This connective tissue type is composed of regularly oriented parallel bundles of **collagen fibers** (CF), where individual bundles are demarcated by parallel rows of **fibroblasts** (F). **Nuclei** (N) of these cells are clearly evident as thin, dark lines, whereas their cytoplasm is only somewhat discernible. With hematoxylin and eosin, the collagen bundles stain a more or less light shade of pink with parallel rows of dark blue nuclei of fibroblasts interspersed among them.

FIGURE 2 Dense regular elastic connective tissue. l.s. Human. Paraffin section. ×270.

This high magnification of a longitudinal section of a thick bundle of elastic tissue shows that **elastic fibers** (EF) are short and are arranged parallel to one another. The ends of these fibers are curled (*arrows*). Although not evident, the spaces between fibers and fiber bundles are occupied by loose connective tissue elements and fibroblasts.

KEY

CF	collagen fiber	**F**	fibroblast
EF	elastic fiber	**N**	nucleus

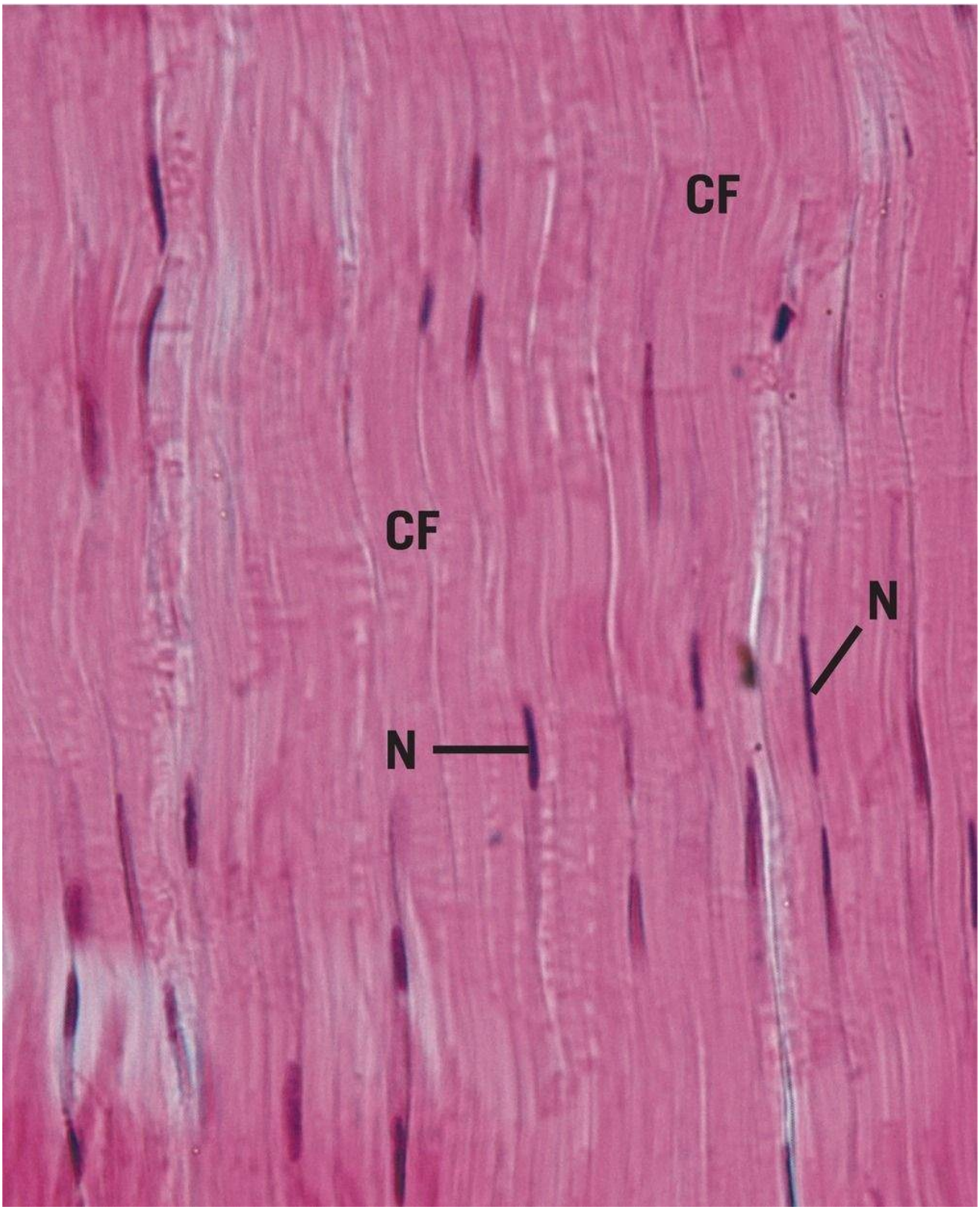

FIGURE 1

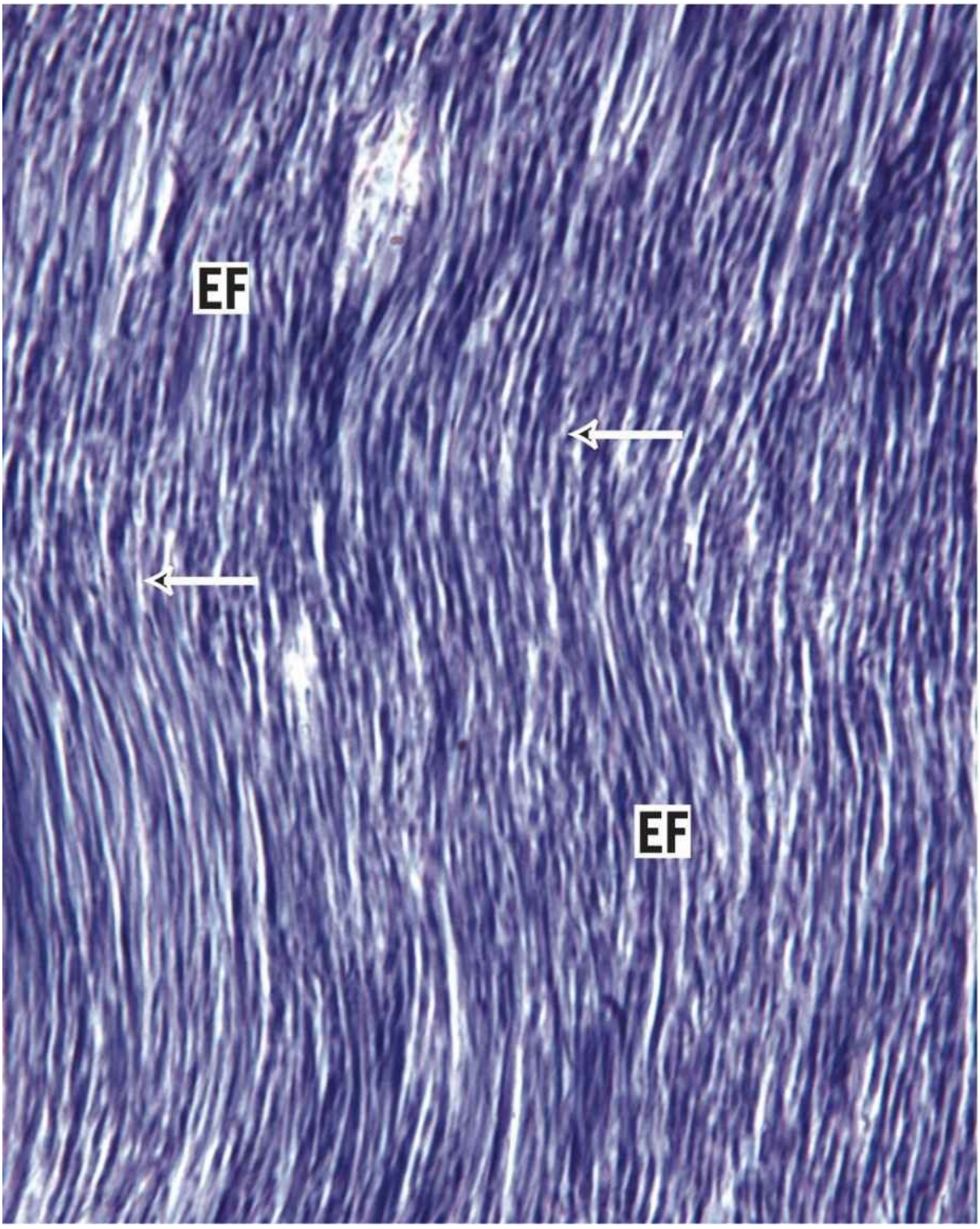

FIGURE 2

Summary of Histologic Organization

I. EMBRYONIC CONNECTIVE TISSUE

A. Mesenchymal Connective Tissue

1. Cells

Stellate to spindle-shaped **mesenchymal cells** have processes that touch one another. Pale scanty cytoplasm with large clear nuclei. Indistinct cell membrane.

2. Extracellular Materials

Delicate, empty-looking matrix, containing fine **reticular fibers**. Small blood vessels are evident.

B. Mucous Connective Tissue

1. Cells

Fibroblasts, with their numerous flattened processes and oval nuclei, constitute the major cellular component. In section, these cells frequently appear spindle shaped and resemble or are identical with mesenchymal cells when viewed with a light microscope.

2. Extracellular Materials

When compared with mesenchymal connective tissue, the intercellular space is filled with coarse **collagen bundles**, irregularly arranged, in a matrix of precipitated jelly-like material.

II. CONNECTIVE TISSUE PROPER

A. Loose (Areolar) Connective Tissue

1. Cells

The most common cell types are **fibroblasts**, whose spindle-shaped morphology closely resembles the next most numerous cells, the **macrophages**. The oval nuclei of macrophages are smaller, darker, and denser than those of fibroblasts. **Mast cells**, located in the vicinity of blood vessels, may be recognized by their size, the numerous small granules in their cytoplasm, and their large, round, centrally located nuclei. Occasional **fat cells** resembling round, empty spaces bordered by a thin rim of cytoplasm may also be present. When sectioned through its peripherally squeezed, flattened nucleus, a fat cell has a ring-like appearance.

Additionally, in certain regions such as the subepithelial connective tissue (lamina propria) of the intestines, plasma cells and leukocytes are commonly found. **Plasma cells** are small, round cells with round, acentric nuclei, whose chromatin network presents a clockface (cartwheel) appearance. These cells also display a clear, paranuclear Golgi zone. **Lymphocytes**, **neutrophils**, and occasional **eosinophils** also contribute to the cellularity of loose connective tissue.

2. Extracellular Materials

Slender bundles of long, ribbon-like bands of **collagen fibers** are intertwined by numerous thin, straight, long, branching **elastic fibers** embedded in a watery matrix of **ground substance**, most of which is extracted by dehydration procedures during preparation. **Reticular fibers**, also present, are usually not visible in sections stained with hematoxylin and eosin.

B. Reticular Connective Tissue

1. Cells

Reticular cells are found only in reticular connective tissue. They are stellate in shape and envelop the reticular fibers, which they also manufacture. They possess large, oval, pale nuclei, and their cytoplasm is not easily visible with the light microscope. The other cells in the interstitial spaces are **lymphocytes**, **macrophages**, and other **lymphoid cells**.

2. Extracellular Materials

Reticular fibers constitute the major portion of the intercellular matrix. With the use of a silver stain, they are evident as dark, thin, branching fibers.

C. Adipose Tissue

1. Cells

Unlike other connective tissues, adipose tissue is composed of adipose cells so closely packed together that the normal spherical morphology of these cells becomes distorted. Groups of fat cells are subdivided into lobules by thin sheaths of loose connective tissue septa housing **mast cells**, **endothelial cells** of blood vessels, and other components of **neurovascular elements**.

2. Extracellular Materials

Each fat cell is invested by **reticular fibers**, which, in turn, are anchored to the **collagen fibers** of the connective tissue septa.

D. Dense Irregular Connective Tissue

1. Cells

Fibroblasts, **macrophages**, and cells associated with **neurovascular bundles** constitute the chief cellular elements.

2. Extracellular Materials

Haphazardly oriented thick, wavy bundles of **collagen fibers** as well as occasional **elastic** and **reticular fibers** are found in dense irregular connective tissue.

E. Dense Regular Collagenous Connective Tissue

1. Cells

Parallel rows of flattened **fibroblasts** are essentially the only cells found here. Even these are few in number.

2. Extracellular Materials

Parallel fibers of densely packed **collagen** are regularly arranged in dense regular collagenous connective tissue.

F. Dense Regular Elastic Connective Tissue

1. Cells

Parallel rows of flattened fibroblasts are usually difficult to distinguish in preparations that use stains specific for elastic fibers.

2. Extracellular Materials

Parallel bundles of thick **elastic fibers**, surrounded by slender elements of loose connective tissue, constitute the intercellular components of dense regular elastic connective tissue.

CHAPTER 4

CARTILAGE AND BONE

CHAPTER OUTLINE

GRAPHICS

Graphic 4-1 Compact Bone p. 96
Graphic 4-2 Endochondral Bone Formation p. 97

TABLES

Table 4-1 Cartilage Types, Characteristics, and Locations p. 90
Table 4-2 Principal Factors Released by Osteoblasts and Their Function p. 93

PLATES

Plate 4-1 Embryonic and Hyaline Cartilages. Human p. 98
Figure 1 Embryonic hyaline cartilage
Figure 2 Hyaline cartilage. Trachea. Human
Figure 3 Hyaline cartilage. Human
Figure 4 Hyaline cartilage. Trachea
Plate 4-2 Elastic and Fibrocartilages p. 100
Figure 1 Elastic Cartilage. Epiglottis
Figure 2 Elastic Cartilage. Epiglottis
Figure 3 Elastic Cartilage. Epiglottis
Figure 4 Fibrocartilage. Intervertebral disc
Plate 4-3 Compact Bone p. 102
Figure 1 Decalcified compact bone. Human
Figure 2 Decalcified compact bone. Human
Figure 3 Decalcified compact bone. Human
Figure 4 Uncalcified ground compact bone. Human x.s.
Plate 4-4 Compact Bone and Intramembranous Ossification p. 104
Figure 1 Uncalcified ground bone. Human x.s.
Figure 2 Intramembranous ossification
Figure 3 Intramembranous ossification.
Figure 4 Intramembranous ossification
Plate 4-5 Endochondral ossification p. 106
Figure 1 Epiphyseal ossification center
Figure 2 Endochondral ossification l.s.
Figure 3 Endochondral ossification
Plate 4-6 Endochondral Ossification p. 108
Figure 1 Endochondral ossification
Figure 2 Endochondral ossification
Figure 3 Endochondral ossification x.s.
Plate 4-7 Hyaline Cartilage, Electron Microscopy (EM) p. 110
Figure 1 Hyaline cartilage (EM)
Plate 4-8 Osteoblasts, Electron Microscopy (EM) p. 111
Figure 1 Osteoblasts from long bone (EM)
Figure 2 Osteoblasts (EM)
Plate 4-9 Osteoclast, Electron Microscopy p. 112
Figure 1a Osteoclast from long bone
Figure 1b Osteoclast
Figure 2 Osteoclasts
Review Plate 4-1 p. 114
Figure 1 Decalcified compact bone. Paraffin section. Human l.s.
Figure 2 Undecalcified ground compact bone. Human x.s.
Figure 3 Undecalcified ground compact bone. Human l.s.
Figure 4 Intramembranous ossification. Pig skull. Paraffin section
Review Plate 4-2 p. 116
Figure 1 Undecalcified ground compact bone. Rib. Sharpey's fibers. Human x.s.
Figure 2 Undecalcified ground compact bone. Rib. Sharpey's fibers. Human x.s.

Cartilage and bone form the supporting tissues of the body. In these specialized connective tissues, as in other connective tissues, the extracellular elements dominate their microscopic appearance.

Cartilage

Cartilage forms the supporting framework of certain organs, the articulating surfaces of bones, and the greater part of the fetal skeleton, although most of that will be replaced by bone (see Graphic 4-2).

There are three types of cartilage in the body, namely, hyaline cartilage,

elastic cartilage, and fibrocartilage.

- **Hyaline cartilage** is present at the articulating surfaces of most bones; the C rings of the trachea; and the laryngeal, costal, and nasal cartilages, among others.
- **Elastic cartilage**, as its name implies, possesses a great deal of elasticity, which is due to the elastic fibers embedded in its matrix. This cartilage is located in areas like the epiglottis, external ear and ear canal, and some of the smaller laryngeal cartilages.
- **Fibrocartilage** is present in only a few places, namely, in some symphyses, the eustachian tube, intervertebral (and some articular) discs, and certain areas where tendons insert into bone.

Cartilage is a nonvascular, strong, and somewhat pliable structure composed of a firm matrix of **proteoglycans** whose main **glycosaminoglycans** are chondroitin-4-sulfate and chondroitin-6-sulfate. The fibrous and cellular components of cartilage are embedded in this matrix. The fibers are either solely collagenous or a combination of elastic and collagenous, depending on the cartilage type. The cellular components are the

- **chondrocytes**, which are housed in small spaces known as **lacunae**, interspersed within the matrix, as well as
- **chondroblasts** and **chondrogenic cells**, both of which are located in the dense irregular collagenous connective tissue membrane, known as the **perichondrium**.

It will be seen during the discussion of bone formation that chondrogenic cells have a dual capability: during low oxygen tension (as in poorly vascularized tissues), they can give rise to chondroblasts; however, if the tissue's oxygen tension is high (as in well-vascularized tissue), they can differentiate into osteoprogenitor cells that give rise to osteoblasts.

- The perichondrium has an outer fibrous layer and an inner chondrogenic layer.
- The **fibrous layer**, although poor in cells, is composed mostly of fibroblasts and collagen fibers.
- The inner cellular or **chondrogenic layer** is composed of chondroblasts and chondrogenic cells. The latter give rise to chondroblasts, cells that are responsible for secreting the **cartilage matrix**. It is from this layer that the cartilage may grow **appositionally**.

- As the chondroblasts secrete matrix and fibers around themselves, they become incarcerated in their own secretions and are then termed **chondrocytes**.

The space that they occupy within the matrix is known as a lacuna. These chondrocytes, at least in young cartilage, possess the capacity to undergo cell division, thus contributing to the growth of the cartilage from within (**interstitial growth**). When this occurs, each lacuna may house several chondrocytes and is referred to as a cell nest (**isogenous group**).

- **Hyaline cartilage** is surrounded by a well-defined **perichondrium**. The type II collagen fibers of the matrix of this cartilage are mostly very fine and are, therefore, fairly well masked by the surrounding **glycosaminoglycans**, giving the matrix a smooth, glassy appearance.
- **Elastic cartilage** also possesses a perichondrium. The matrix, in addition to the type II collagen fibers, contains a wealth of coarse elastic fibers that impart to it a characteristic appearance.
- **Fibrocartilage** differs from elastic and hyaline cartilage in that it has no perichondrium. Additionally, the chondrocytes are smaller and are usually oriented in parallel longitudinal rows. The matrix of this cartilage contains a large number of thick type I collagen fiber bundles between the rows of chondrocytes. The characteristics and locations of the three types of cartilage are presented in Table 4-1.

Table 4-1 Cartilage Types, Characteristics, and Locations

Type	Characteristics	Perichondrium	Locations (Major Samples)
Hyaline	Chondrocytes arranged in groups within a basophilic matrix containing type II collagen	Usually present except at articular surfaces	Articular ends of long bones, ventral rib cartilage, templates for endochondral bone formation
Elastic	Chondrocytes compacted in matrix containing type II collagen and elastic fibers	Present	Pinna of the ear, auditory canal, laryngeal cartilages
Fibrocartilage	Chondrocytes arranged in rows in an acidophilic matrix containing type I collagen bundles in rows	Absent	Intervertebral discs, pubic symphysis

Bone

Bone has many functions, including support, protection, mineral storage, and hemopoiesis. At the specialized cartilage-covered ends, it permits articulation or movement. Bone, a vascular connective tissue consisting of cells and calcified

extracellular materials, may be dense (compact) or sponge-like (cancellous).

- **Cancellous bone**, like that present inside the epiphyses (heads) of long bones, is always surrounded by compact bone.
    - Cancellous bone has large, open spaces surrounded by thin, anastomosing plates of bone.
        - The large spaces are **marrow spaces**, and the plates of bones, known as **spicules** (if smaller) or **trabeculae** (if larger), are composed of several layers or **lamellae** of bone.
- Compact bone is much more dense than cancellous bone. Its spaces are much reduced in size, and its lamellar organization is much more precise and thicker.
- The calcified matrix is composed of 50% minerals (mostly **calcium hydroxyapatite**) and 50% organic matter (**collagen**, **proteoglycans**, and **protein-associated glycosaminoglycans**) and bound water.

Bone is always covered and lined by soft connective tissues. The marrow cavity is lined by an **endosteum** composed of **osteoprogenitor cells**, **osteoblasts**, and occasional **osteoclasts**. The periosteum covering the bone surface is composed of an outer fibrous layer consisting mainly of collagen fibers and populated by fibroblasts. The inner osteogenic layer consists of some collagen fibers and mostly osteoprogenitor cells and their progeny, the osteoblasts. The periosteum is affixed to bone via **Sharpey's fibers**, collagenous bundles trapped in the calcified bone matrix during ossification.

Bone matrix is produced by osteoblasts, cells derived from their less differentiated precursors, the **osteoprogenitor cells**. As osteoblasts elaborate bone matrix, they become trapped, and as the matrix calcifies, the trapped osteoblasts become known as **osteocytes**. Osteocytes, occupying lenticular-shaped spaces known as **lacunae**, possess long processes that are housed in tiny canals or tunnels known as **canaliculi**. Since bone, unlike cartilage, is a vascular hard tissue whose blood vessels penetrate and perforate it, canaliculi eventually open into channels known as **haversian canals** housing the blood vessels. Each haversian canal with its surrounding lamellae of bone containing canaliculi radiating to it from the osteocytes trapped in the lacunae is known as an **osteon** or **haversian canal system**.

The canaliculi of the osteon extend to the haversian canal in order to exchange cellular waste material for nutrients and oxygen. Haversian canals, which more or less parallel the longitudinal axis of long bones, are connected to

each other by **Volkmann's canals**.

The bony lamellae of compact bone are organized into four lamellar systems:

- **external** and **internal circumferential lamellae**,
- **interstitial lamellae**, and
- the **osteons** (see Graphic 4-1).

Osteogenesis

Histogenesis of bone occurs via either **intramembranous** or **endochondral ossification**. The former arises in a richly vascularized mesenchymal membrane where **mesenchymal cells** differentiate into osteoblasts (possibly via osteoprogenitor cells), which begin to elaborate bone matrix, thus forming trabeculae of bone.

- As more and more trabeculae form in the same vicinity, they will become interconnected.
- As they fuse with each other, they form **cancellous bone**, the peripheral regions of which will be remodeled to form **compact bone**.
- The surfaces of these trabeculae are populated with osteoblasts.
- Frequently, an additional cell type, the **osteoclast**, may be present.
- These large, multinucleated cells, derived from **monocyte precursors**, are found in shallow depressions on the trabecular surface (**Howship's lacunae**) and function to resorb bone.
- It is through the integrated interactions of osteoclasts and osteoblasts that bone is remodeled.

The region of the mesenchymal membrane that does not participate in the ossification process will remain the soft tissue component of bone (i.e., periosteum, endosteum).

Newly formed bone is called **primary** or **woven bone**, since the arrangement of collagen fibers lacks the precise orientation present in older bone. The integrated interaction between osteoblasts and osteoclasts will act to replace the woven bone with **secondary** or **mature bone**.

- **Endochondral ossification**, responsible for the formation of long and short bones, relies on the presence of a hyaline cartilage model that is used as a template on and within which bone is made (see Graphic 4-2).
    - However, it must be appreciated that cartilage does **not** become bone.

Instead, a **bony subperiosteal collar** is formed (via intramembranous ossification) around the midriff of the cartilaginous template. This collar increases in width and length.

- The **chondrocytes** in the center of the template hypertrophy and resorb some of their matrix, thus enlarging their lacunae so much that some lacunae become confluent.
- The **hypertrophied chondrocytes**, subsequent to assisting in calcification of the cartilage, degenerate and die.
- The newly formed spaces are invaded by the **periosteal bud** (composed of blood vessels, mesenchymal cells, and osteoprogenitor cells).
- Osteoprogenitor cells differentiate into osteoblasts, and these cells elaborate a bony matrix on the surface of the calcified cartilage.
- As the subperiosteal bone collar increases in thickness and length, osteoclasts resorb the calcified cartilage-calcified bone complex, leaving an enlarged space, the future marrow cavity (which will be populated by marrow cells).
- The entire process of ossification will spread away from this primary ossification center, and eventually, most of the cartilage template will be replaced by bone, forming the **diaphysis** of a long bone.
- The formation of the **bony epiphyses** (secondary ossification center) occurs in a modified fashion so that a cartilaginous covering may be maintained at the articular surface.

The growth in length of a long bone is due to the presence of epiphyseal plates of cartilage located between the epiphysis and the diaphysis.

Histophysiology

I. CARTILAGE

A. Cartilage Matrix

Hyaline cartilage is an avascular connective tissue whose pliable matrix provides a conduit for nutrients and waste products to and from its

perichondrium and its chondrocytes. The matrix consists of **type II collagen**, as well as small amounts of types IX, X, and XI collagen, embedded in an amorphous ground substance composed of the glycosaminoglycan, **hyaluronic acid**, to which proteoglycans are bound, forming **aggrecans aggregates**. The glycosaminoglycan components of the proteoglycans are mainly **heparan sulfate**, **chondroitin-4-sulfate** and **chondroitin-6-sulfate**. The acidic nature, combined with the enormous size of aggrecan aggregates, results in these molecules possessing huge **domains** and tremendous capacity for binding cations, principally Na^+ ions, which in turn attract water. Additionally, the matrix contains **glycoproteins**, specifically, **chondronectin**, that help the cells maintain contact with the matrix. Chondrocytes are scattered throughout the matrix in small spaces known as **lacunae**. Each lacuna is surrounded by a 50-μm wide collagen-poor matrix, known as the **territorial matrix**; the remaining matrix outside the territorial matrix is known as the **interterritorial matrix**. A narrow region (3 to 5-μm wide) of the territorial matrix, just adjacent the lacuna, is known as the **pericellular capsule**, which is believed to be rich in types IX, X, and XI collagen.

Elastic cartilage is similar to hyaline cartilage, but it also possesses **elastic fibers**. **Fibrocartilage** possesses no perichondrium, only a limited amount of acidophilic matrix, and an abundance of **type I collagen** arranged in parallel rows.

B. Chondrocytes

The **chondrocytes** of hyaline and elastic cartilage resemble each other, in that they may be arranged individually in their **lacunae** or in **cell nests** (in young cartilage). Peripherally located chondrocytes are lenticular in shape, whereas those located centrally are round. The cells completely fill their lacunae. They possess an abundance of glycogen, frequent large lipid droplets, and a well-developed protein synthetic machinery (rough endoplasmic reticulum, Golgi apparatus, trans-Golgi network), as well as mitochondria, since these cells continuously turn over the cartilage matrix. In order for these cells to manufacture type II collagen and the other components of the cartilage matrix, these cells need **Sox9**, a transcription factor.

II. BONE

A. Bone Matrix

Bone is a **calcified**, vascular connective tissue. Its cells are located in the surrounding periosteum, in the endosteal lining, or within lenticular cavities called **lacunae**. Tiny channels known as **canaliculi**, housing slender processes of osteocytes, convey nutrients, hormones, and other necessary substances to the osteocyte.

The organic matrix of bone is composed mainly of **type I collagen** (as much as 90% of the organic components), sulfated **GAGs**, **proteoglycans**, and some **glycoproteins**. The matrix of collagen is calcified with **calcium hydroxyapatite** crystals, making bone one of the hardest substances in the body. The presence of these crystals makes bone the body's storehouse of calcium, phosphate, and other inorganic ions. Thus, bone is in a dynamic state of flux, continuously gaining and losing inorganic ions to maintain the body's calcium and phosphate homeostasis.

B. Cells of Bone

1. Osteoprogenitor Cells

Osteoprogenitor cells are flattened, undifferentiated-appearing cells located in the cellular layer of the periosteum, in the endosteum, and lining the haversian canals. They give rise to osteoblasts under the influence of **transforming growth factor-β** and **bone morphogenic protein-6** (**BMP-6**). However, under hypoxic conditions, osteoprogenitor cells become **chondrogenic cells**; therefore, these two cells are really the same cell that express different factors under differing oxygen tension.

2. Osteoblasts

Osteoblasts are cuboidal to low columnar cells responsible for the synthesis of bone matrix. As they elaborate bone matrix, they become surrounded by the matrix and then become osteocytes trapped in their lacunae. The bone matrix is calcified due to the seeding of the matrix via **matrix vesicles** derived from osteoblasts. When osteoblasts are quiescent, they lose much of their protein synthetic machinery and resemble osteoprogenitor cells. Osteoblasts function in the control of bone matrix mineralization and are also responsible for the formation, recruitment, and maintenance of osteoclasts as well as for the initiation of bone resorption. Osteoblasts possess **parathyroid receptors** on their cell membrane, and in the presence of **parathormone**, they release **macrophage colony–stimulating factor** that induces the formation of osteoclast

precursors. Additionally, osteoblasts have expressed on their cell surface **RANKL (receptor for activation of nuclear factor kappa B**), a molecule that when contacted by the preosteoclast's surface-bound **RANK** induces preosteoclasts to differentiate into osteoclasts. **Osteoclast-stimulating factor**, also released by osteoblasts, activate osteoclasts to begin resorbing bone. In order for the osteoclast to attach to bone in a secure fashion, they form a sealing zone on the bone surface, and the formation of this tight adherence is facilitated by another osteoblast-derived factor, **osteopontin** (see Table 4-2). But before the osteoclast can adhere to the bone surface, the osteoblasts must resorb the noncalcified bone matrix that covers the bone surface, and then the osteoblast must leave to provide an available bone surface for the osteoclasts.

Table 4-2 Principal Factors Released by Osteoblasts and Their Function

Factors	Function
Receptor for the activation of RANKL	Binds to RANK on the osteoclast precursor cell membrane causing it to differentiate into osteoclast
M-CSF	Binds to receptors on osteoclast precursors causing them to divide and express RANK on their cell membranes
Alkaline phosphatase	Functions in bone formation
IGF-1 receptors	IGF-1 binds to this receptor to encourage bone formation.
PTH receptor	When PTH binds to these receptors, it induces osteoblasts to release RANKL and osteoclast-stimulating factor.
Osteocalcin	Assists in mineralization of the bone matrix
Osteopontin	Assists osteoclasts in forming the sealing zone
Osteonectin	Facilitates the binding of calcium hydroxyapatite crystals to type I collagen of the bone matrix
Bone sialoprotein	Facilitates the adherence of osteoblasts to bone matrix
Osteoprotegerin	Interacts with RANKL, thus inhibiting osteoclast formation, and inactivates osteoclast function
Osteoclast-stimulating factor	Stimulates osteoclast to actively resorb bone
IL-6	Assists in recruiting and differentiation of preosteoclasts
IL-1	Assists in mitotic activity of osteoclast precursors

RANK, receptor for the activation of nuclear factor κ B; RANKL, receptor for the activation of nuclear factor κ B ligand; M-CSF, macrophage colony–stimulating factor; IGF-1, insulin-like growth factor; PTH, parathyroid hormone; IL, interleukin.

3. Osteocytes

Osteocytes are flattened, discoid cells located in **lacunae**; they are responsible for the maintenance of bone. Their cytoplasmic processes contact and form **gap junctions** with processes of other osteocytes within canaliculi; thus, these cells sustain a communication network, so that a large population of osteocytes are able to respond to blood calcium levels as well as to **calcitonin** and **parathormone**, released by the thyroid and parathyroid glands, respectively. Thus, these cells are responsible for the short-term calcium and phosphate homeostasis of the body. Osteocytes are derived from osteoblasts that have surrounded themselves with the bone matrix that they produced. Two transcription factors have been implicated in the transformation of osteoblasts to osteocytes, namely, **Cbfa1/Runx2** and **osterix**. Both of these factors are essential for the normal development of mammalian skeleton. As the differentiation occurs, the membrane-bound alkaline phosphatase is no longer expressed.

4. Osteoclasts

Osteoclasts are large, multinucleated cells derived from monocyte precursors that are responsible for the resorption of bone. As they remove bone, they appear

to occupy a shallow cavity, **Howship's lacuna**. Osteoclasts have four regions, the basal zone, ruffled border, vesicular zone, and clear zone. The **basal zone** houses nuclei and organelles of the cell; the **ruffled border**, composed of finger-like processes that are suspended in the subosteoclastic compartment where the resorption of bone is actively proceeding. The ruffled border possesses many **proton pumps** that deliver hydrogen ions from the osteoclast into the subosteoclastic compartment. Additionally, **aquapores** and **chloride channels** permit the delivery of water and chloride ions, respectively, forming a concentrated solution of HCl in the subosteoclastic compartment, thus decalcifying bone. Enzymes are delivered via vesicles into the subosteoclastic compartment to degrade the organic components of bone. The by-products of degradation are endocytosed by endocytic vesicles and are used by the osteoclast or are exocytosed into the extracellular space where they enter vascular system for distribution to the rest of the body. The **vesicular zone** houses numerous vesicles that ferry material both in and out of the cell from and to the subosteoclastic compartment. The **clear zone**, the fourth region of the cell, is where the osteoclast forms a seal with the bone, isolating the subosteoclastic compartment from the external milieu.

The osteoclast **cell membrane** also possesses **calcitonin receptors**. When calcitonin is bound to the receptors, these cells become inhibited, stop bone resorption, leave the bone surface, and dissociate into individual cells or disintegrate and are eliminated by macrophages.

Cooperation between osteoclasts and osteoblasts is responsible not only for the formation, remodeling, and repair of bone but also for the long-term maintenance of calcium and phosphate homeostasis of the body.

CLINICAL CONSIDERATIONS

Cartilage Degeneration

Hyaline cartilage begins to degenerate when the chondrocytes hypertrophy and die, a natural process but one that accelerates with aging. This results in decreasing mobility and joint pain.

Vitamin Deficiency

- **Deficiency in vitamin A** inhibits proper bone formation and growth, while an excess accelerates ossification of the epiphyseal plates producing small stature.

- **Deficiency in vitamin D**, which is essential for absorption of calcium from the intestine, results in poorly calcified (soft) bone—rickets in children and osteomalacia in adults. When in excess, bone is resorbed.
- **Deficiency in vitamin C**, which is necessary for collagen formation, produces scurvy—resulting in poor bone growth and repair.

Hormonal Influences on Bone

Calcitonin inhibits bone matrix resorption by altering osteoclast function, thus preventing calcium release. Parathyroid hormone activates osteoblasts to secrete osteoclast-stimulating factor, thus activating osteoclasts to increase bone resorption resulting in increased blood calcium levels. If in excess, bones become brittle and are susceptible to fracture.

Paget's Disease of Bone

Paget's disease of bone is a generalized skeletal disease that usually affects older people. Often, the disease has a familial component and its results are thickened, but softer bones of the skull and extremities. It is usually asymptomatic and is frequently discovered after radiographic examination prescribed for other reasons or as a result of blood chemistry showing elevated alkaline phosphatase levels.

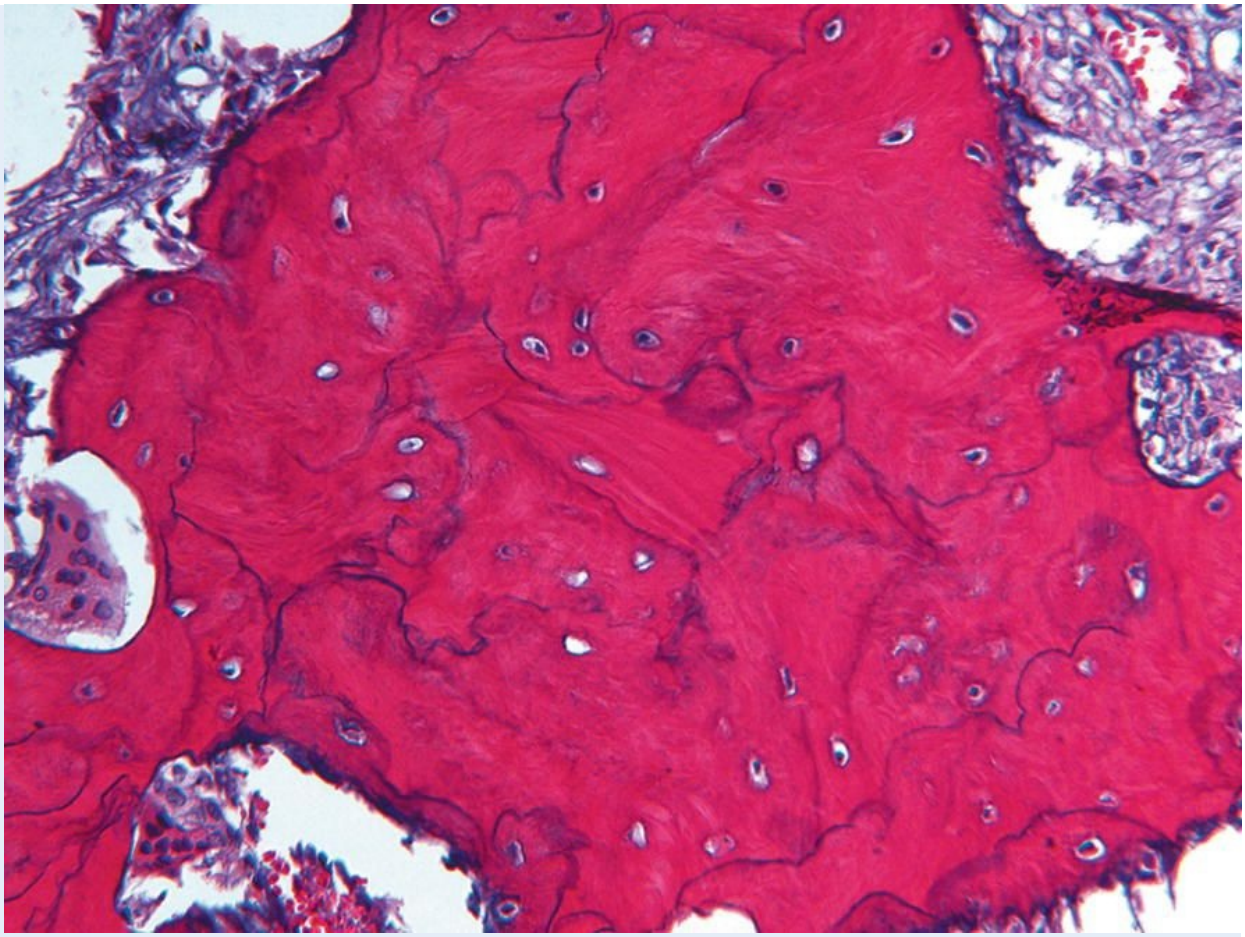

Note that the cement lines that surround haversian canal systems are well defined but irregular in morphology. The osteocytes in their lacunae as well as the peripheral osteoblasts, along with the large osteoclasts in their Howship's lacunae, are clearly evident. (Reprinted from Rubin E, Strayer DS, et al., eds. Rubin's Pathology: Clinicopathologic Foundations of Medicine, 7th ed. Baltimore: Lippincott Williams & Wilkins, 2014. p. 1341, with permission.)

Osteoporosis

Osteoporosis is a decrease in bone mass arising from lack of bone formation or from increased bone resorption. It occurs commonly in old age because of decreased growth hormone and in postmenopausal women because of decreased estrogen secretion. In the latter, estrogen binding to receptors on osteoblasts stimulate the secretion of bone matrix. Without sufficient estrogen, osteoclastic activity reduces bone mass without the concomitant formation of bone, therefore making the bones more liable to fracture.

Osteopetrosis

Osteopetrosis is a constellation of heritable disorders that result in denser bones with possible skeletal malformations. The disease may be the early-onset type or the delayed-onset type. The early-onset type may begin in infancy and can result in early death due to anemia, uncontrollable bleeding, and rampant infection. The delayed-onset type of osteopetrosis may be quite mild exhibiting no clinical symptoms, but thickening of the bones and slight facial deformities may be evident. As the bones become thicker, the diameters of the foramina become smaller and nerves passing through those constricted openings may become compressed and cause considerable pain.

Osteomalacia

Osteomalacia is a condition in the adult that resembles rickets that occur in children who have depressed vitamin D levels and, consequently, cannot absorb enough calcium in their gastrointestinal tract. This condition is difficult to diagnose because initially the patient presents with nonspecific symptoms that range from aches and pains to muscle weakness. Once advanced stages of osteomalacia are reached, the symptoms include deep bone pain, difficulty in walking, and bone fractures. Histologic pictures of cancellous bone present overly thin trabeculae of bone with prominent Howship's lacunae occupied by osteoclasts and the presence of exceptionally thick osteoid over the thin calcified bony trabeculae and spicules.

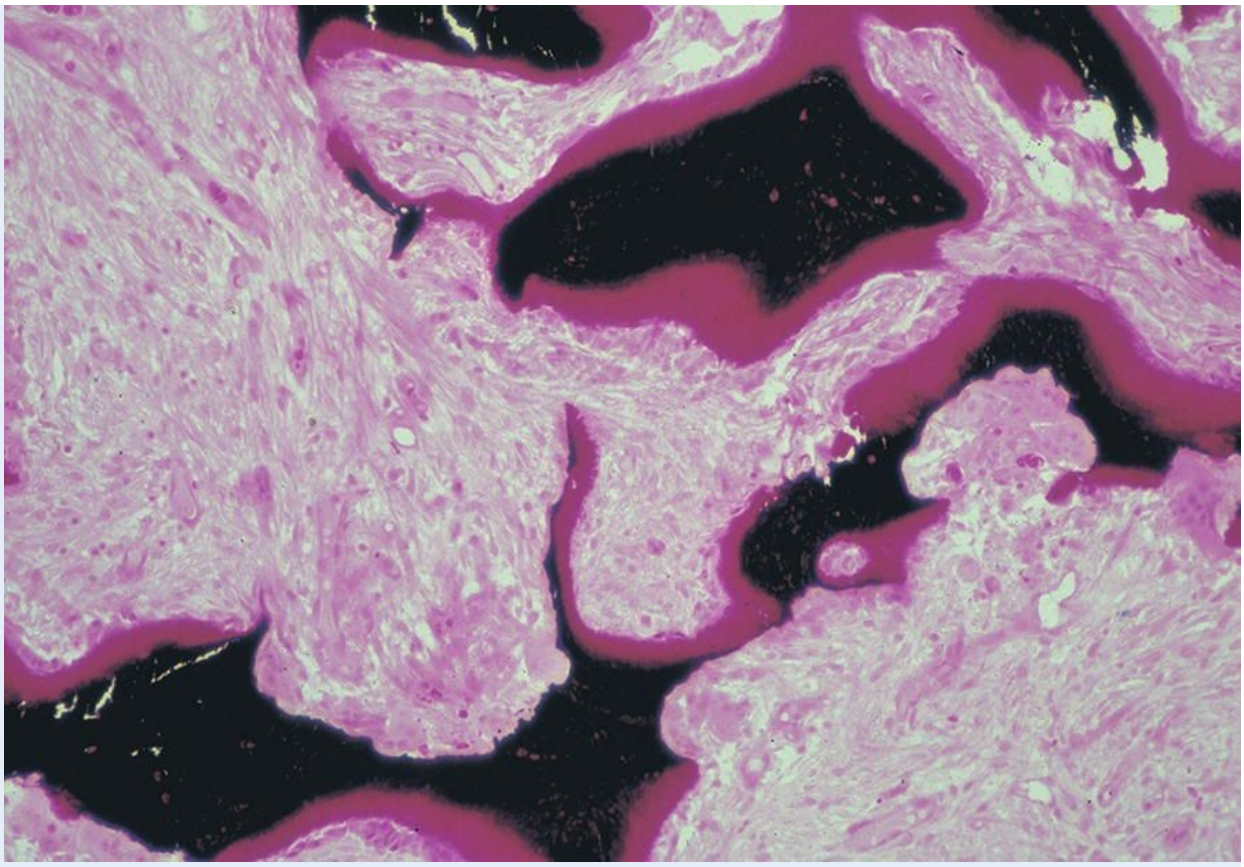

Observe the large marrow spaces and the thin calcified bone (black) in the histologic image of osteomalacia. Note the very thick osteoid (magenta-colored homogeneous material) covering the calcified bony trabeculae. Osteoclastic activity is apparent in the scalloped indentation on the middle right of the image. (Reprinted from Rubin E, Strayer DS, et al., eds. Rubin's Pathology: Clinicopathologic Foundations of Medicine, 7th ed. Baltimore: Lippincott Williams & Wilkins, 2014. p. 1338, with permission.)

Chondrosarcoma

Chondrosarcoma, a malignant tumor that develops in existing cartilage or bone, is more frequently present in males, and is one of the most common cancers of bone. There are three types of chondrosarcoma, depending on their location. The most common type is known as **central chondrosarcoma** because it develops in the marrow cavity and patients are usually in their 40s or 50s when the tumor makes its appearance; the next most common is **peripheral chondrosarcoma**, because it makes its initial appearance outside and then invades the bone and patients are usually in their early twenties; the least common form is known as the juxtacortical chondrosarcoma, it begins its development in the region of the metaphysis and invades the bone, patient

suffering from this type of chondrosarcoma are in their mid 40s. Clinical symptoms are pain localized to the site of the lesion, and histologic examinations display the presence of malignant chondrocytes in a matrix that resembles that of hyaline cartilage.

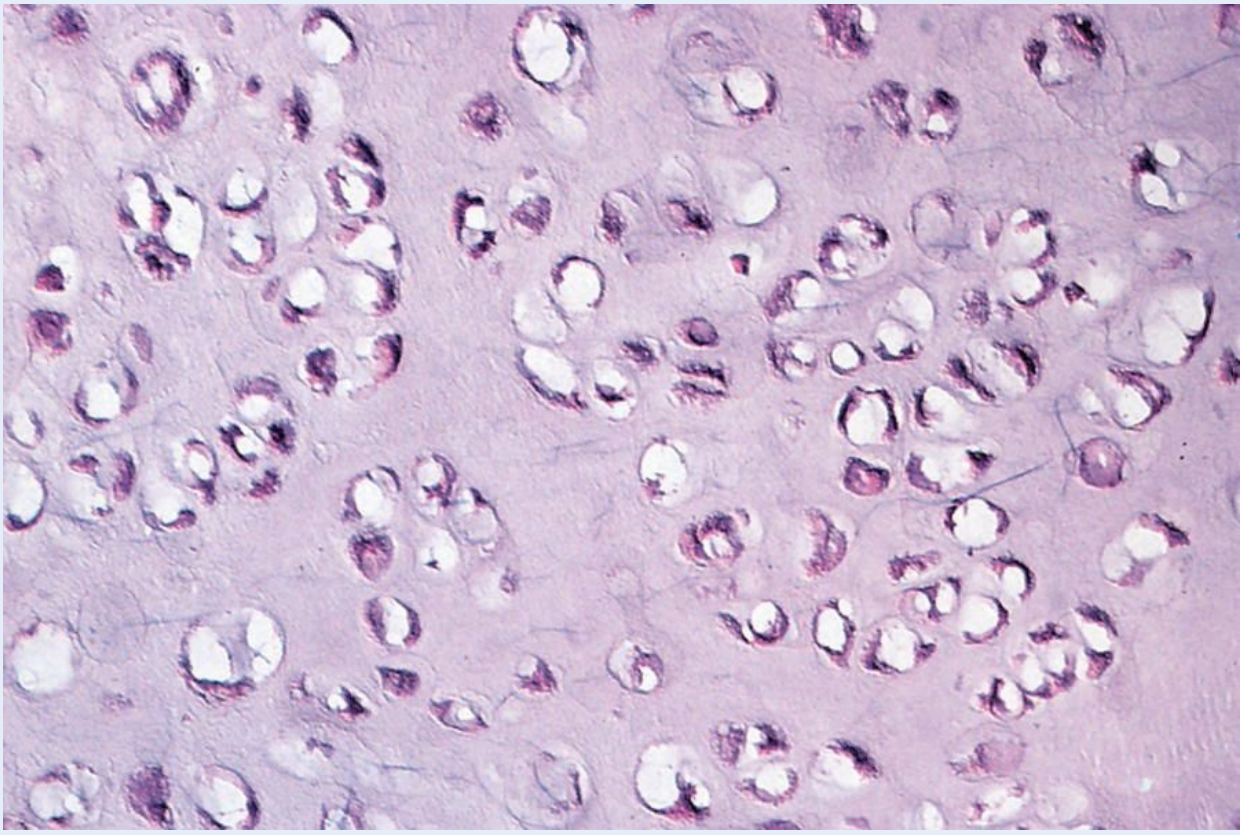

Observe the dense population of atypical chondrocytes dispersed within the hyaline cartilage-like matrix in this section from a patient suffering from chondrosarcoma. (Reprinted from Rubin E, Strayer DS, et al., eds. Rubin's Pathology: Clinicopathologic Foundations of Medicine, 7th ed. Baltimore: Lippincott Williams & Wilkins, 2014. p. 1353, with permission.)

GRAPHIC 4-1 Compact Bone

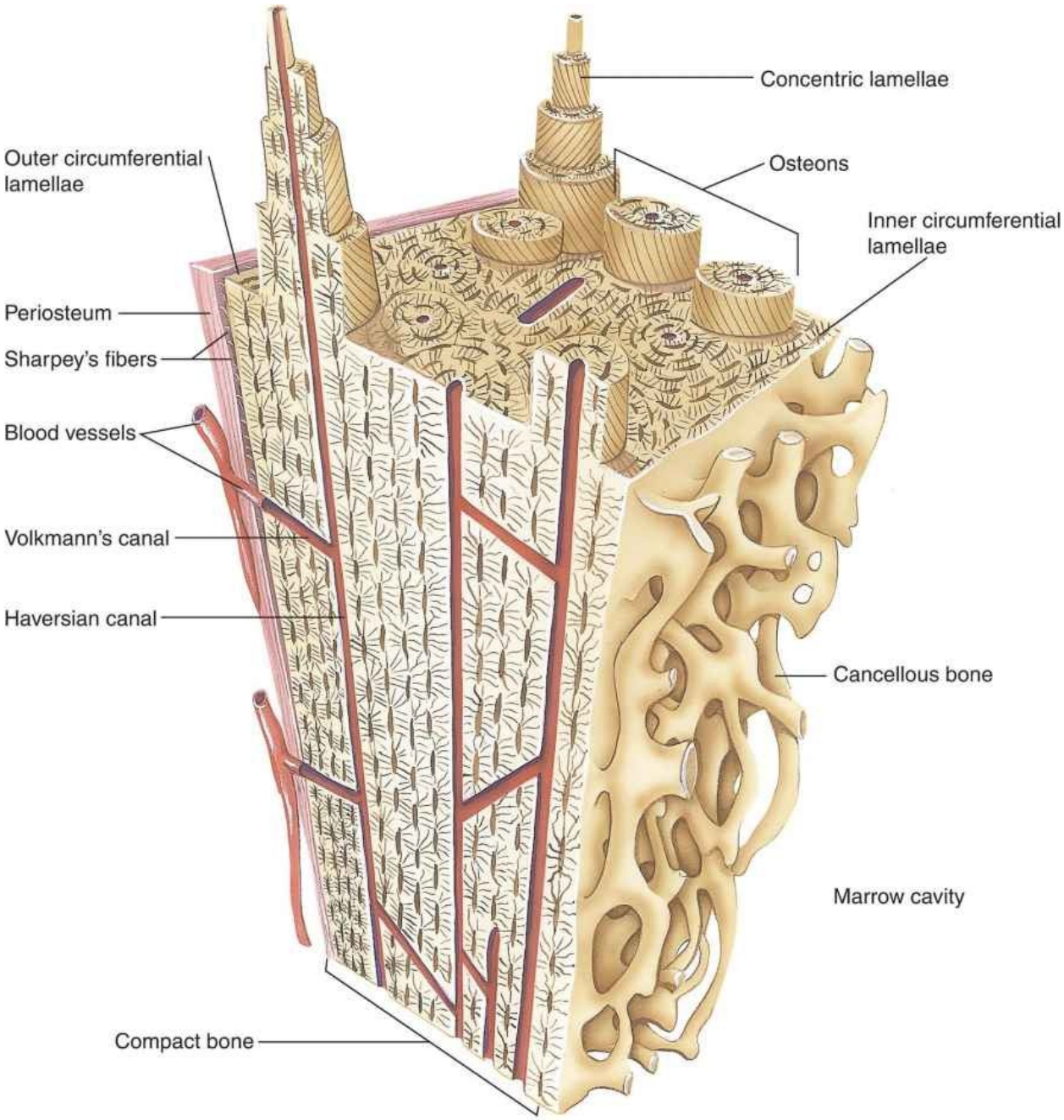

Compact Bone

Compact bone is surrounded by dense irregular collagenous connective tissue, the **periosteum**, which is attached to the **outer circumferential lamellae** by **Sharpey's fibers**. Blood vessels of the periosteum enter the bone via larger nutrient canals or small **Volksmann's canals**, which not only convey blood vessels to the **Haversian canals** of **osteons** but also interconnect adjacent Haversian canals. Each osteon is composed of concentric lamellae of bone whose collagen fibers are arranged so that they are perpendicular to those of contiguous lamellae. The **inner circumferential lamellae** are lined by endosteal lined cancellous bone that protrudes into the marrow cavity.

GRAPHIC 4-2 Endochondral Bone Formation

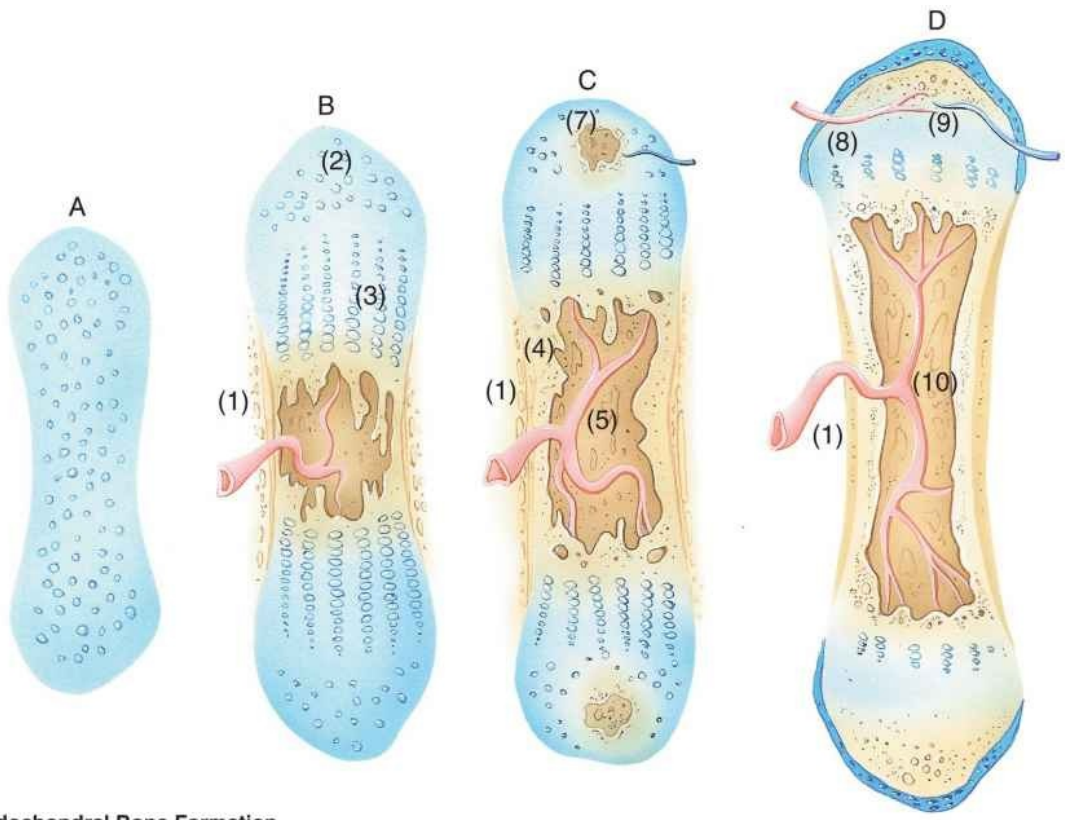

Endochondral Bone Formation
A. Endochondral bone formation requires the presence of a hyaline cartilage model.

B. Vascularization of the diaphysis perichondrium (1) results in the transformation of chondrogenic cells to osteogenic cells, resulting in the formation of a **subperiosteal bone collar** (1) (via intramembranous bone formation), which quickly becomes perforated by osteoclastic activity. Chondrocytes in the center of the cartilage hypertrophy (3), and their lacunae become confluent.

C. The subperiosteal bone collar (1) increased in length and width, the confluent lacunae are invaded by the **periosteal bud** (4), and osteoclastic activity forms a primitive marrow cavity (5) whose walls are composed of calcified cartilage-calcified bone complex. The epiphyses display the beginning of **secondary ossification centers** (7).

D and E. The subperiosteal bond collar (1) has become sufficiently large to support the developing long bone, so that much of the cartilage has been resorbed, with the exception of the **epiphyseal plate** (8) and the covering of the epiphyses. Ossification in the epiphyses occurs from the center (9), thus the vascular periosteum (11) does not cover the cartilaginous surface. Blood vessels (12) enter the **epiphyses**, without vascularizing the cartilage. In the diaphysis blood vessels ramify to form the vascular network (13) around which spongy bone will be formed.

PLATE 4-1 Embryonic and Hyaline Cartilages

FIGURE 1 Embryonic hyaline cartilage. Pig. Paraffin section. ×132.

The developing hyaline cartilage is surrounded by **embryonic connective tissue** (ECT). Mesenchymal cells have participated in the formation of this cartilage. Note that the developing **perichondrium** (P), investing the cartilage, merges both with the embryonic connective tissue and with the cartilage. The chondrocytes in their lacunae are round, small cells packed closely together (*arrow*), with little intervening homogeneously staining matrix (*arrowheads*).

FIGURE 2 Hyaline cartilage. Trachea. Monkey. Paraffin section. ×132.

The trachea is lined by **a pseudostratified ciliated columnar epithelium** (Ep). Deep to the epithelium, observe the large, blood-filled **vein** (V). The lower half of the photomicrograph presents hyaline cartilage whose **chondrocytes** (C) are disposed in **isogenous groups** (IG) indicative of interstitial growth. Chondrocytes are housed in spaces known as lacunae. Note that the territorial matrix (*arrow*) in the vicinity of the lacunae stains darker than the interterritorial matrix (*asterisk*). The entire cartilage is surrounded by **a perichondrium** (P).

FIGURE 3 Hyaline cartilage. Rabbit. Paraffin section. ×270.

The perichondrium is composed of **fibrous** (F) and **chondrogenic** (CG) layers. The former is composed of mostly collagenous fibers with a few fibroblasts, whereas the latter is more cellular, consisting of **chondroblasts** and **chondrogenic cells** (*arrows*). As chondroblasts secrete matrix, they become surrounded by the intercellular substance and are consequently known as **chondrocytes** (C). Note that chondrocytes at the periphery of the cartilage are small and elongated, whereas those at the center are large and ovoid to round (*arrowhead*). Frequently, they are found in **isogenous groups** (IG).

FIGURE 4 Hyaline cartilage. Trachea. Monkey. Plastic section. ×270.

The pseudostratified ciliated columnar epithelium displays numerous goblet cells (*arrows*). The cilia, appearing at the free border of the epithelium, are clearly evident. Note how the subepithelial **connective tissue** (CT) merges with the **fibrous perichondrium** (F). The **chondrogenic layer** of the perichondrium (Cg) houses chondrogenic cells and chondroblasts. As chondroblasts surround themselves with matrix, they become trapped in lacunae and are referred to as **chondrocytes** (C). At the periphery of the cartilage, the chondrocytes are flattened, whereas toward the interior, they are round to oval. Due to the various histologic procedures, some of the chondrocytes fall out of their lacunae, which then appear as empty spaces. Although the **matrix** (M) contains many collagen fibrils, they are masked by the glycosaminoglycans; hence, the matrix appears homogeneous and smooth. The proteoglycan-rich lining of the lacunae is responsible for the more intense staining of the territorial matrix, which is particularly evident in Figures 2 and 3.

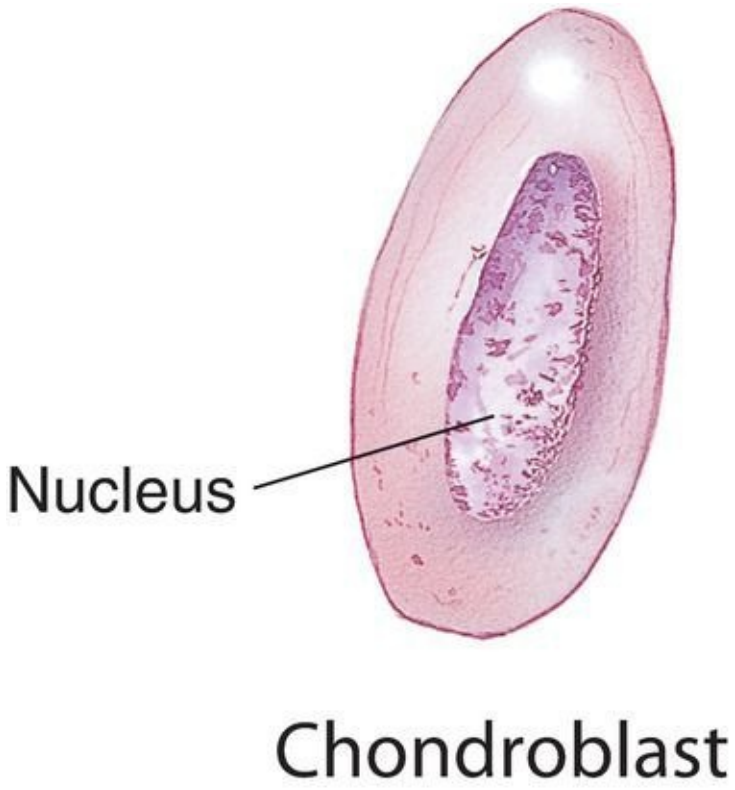

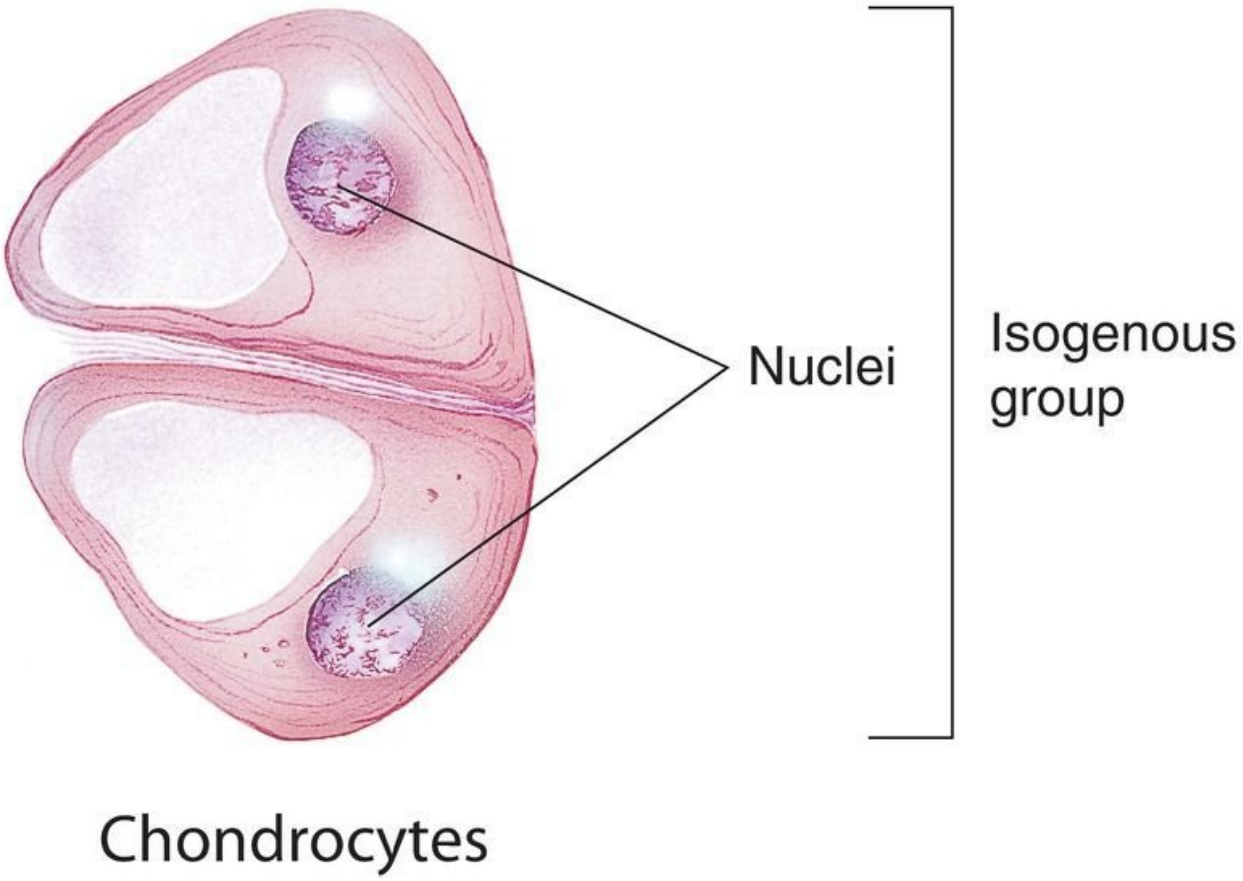

KEY

C	chondrocyte	**Ep**	pseudostratified ciliated columnar epithelium	**P**	perichondrium
Cg	chondrogenic perichondrium	**F**	fibrous perichondrium	**V**	vein
CT	connective tissue	**IG**	isogenous group		
ECT	embryonic connective tissue	**M**	matrix		

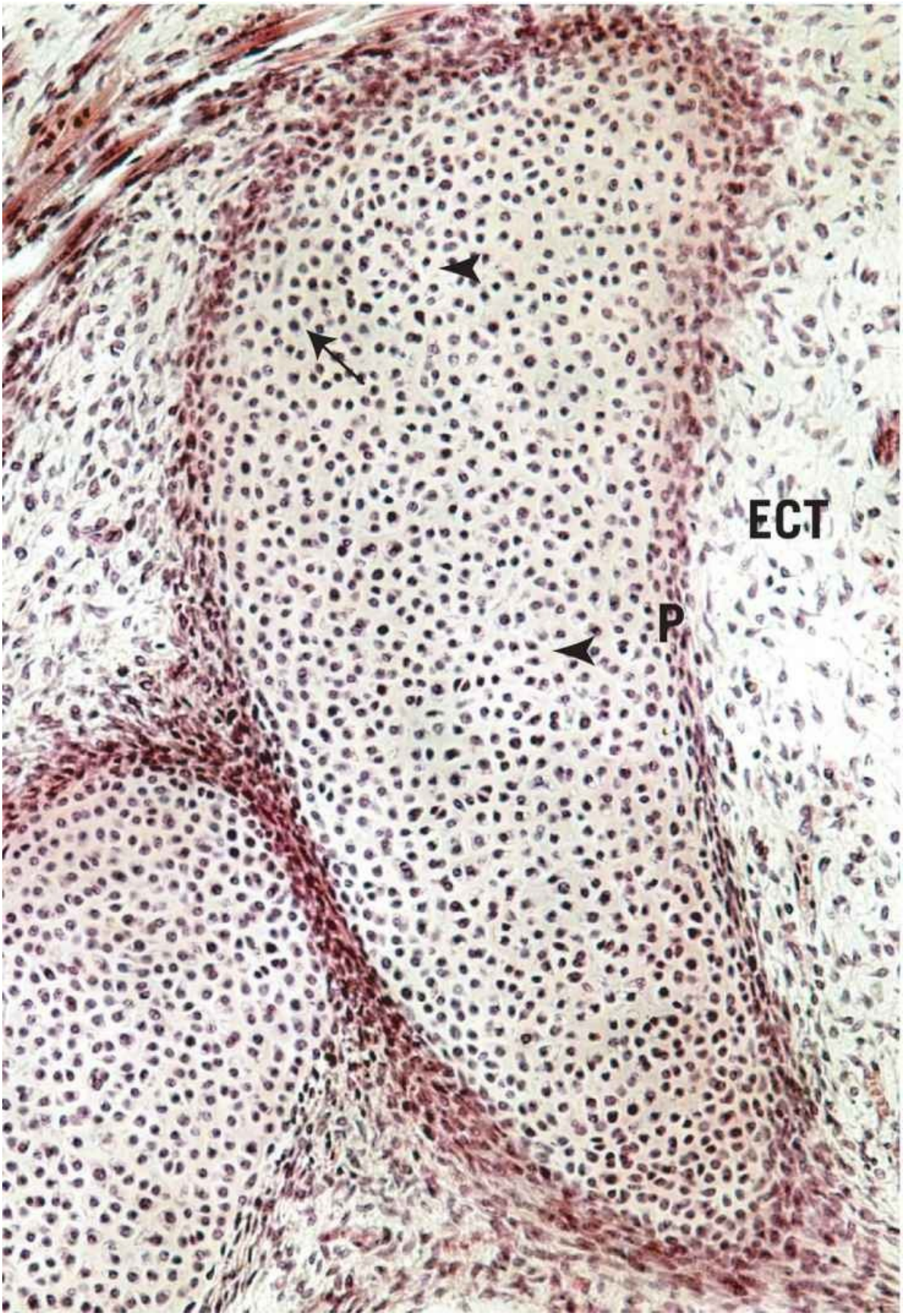
ECT
P

FIGURE 1

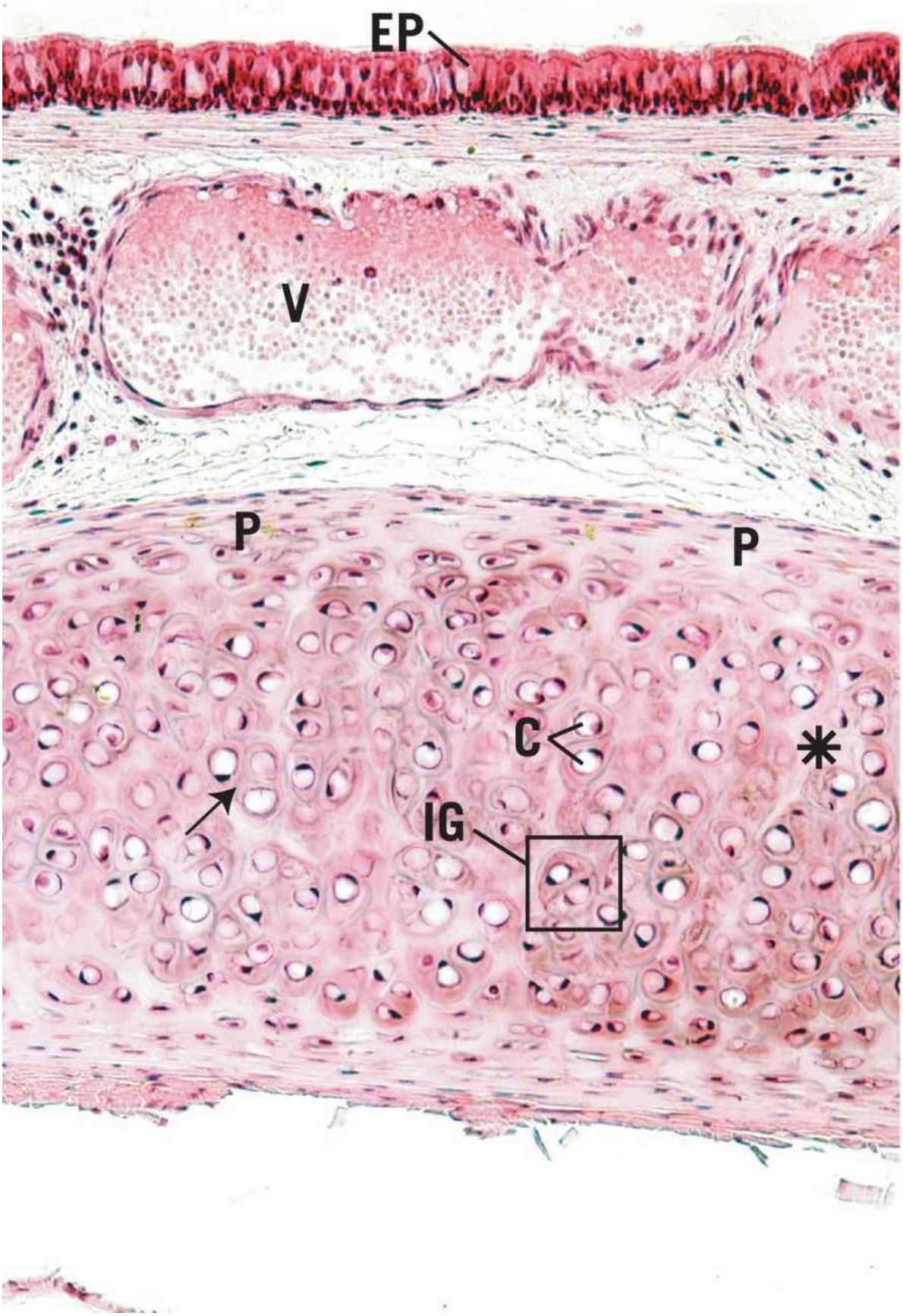
EP
V
P
P
C
IG

FIGURE 2

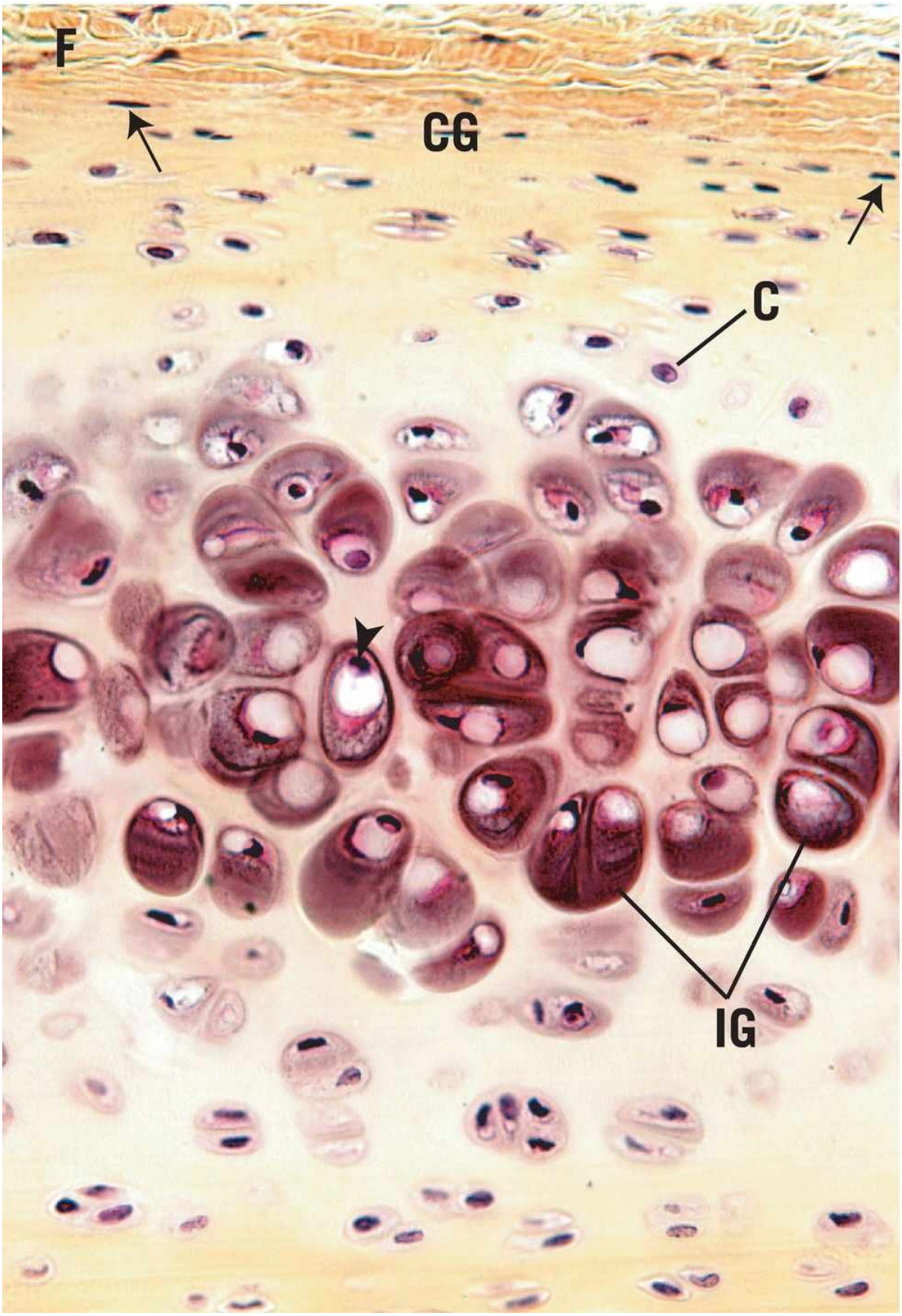
F
CG
C
IG

FIGURE 3

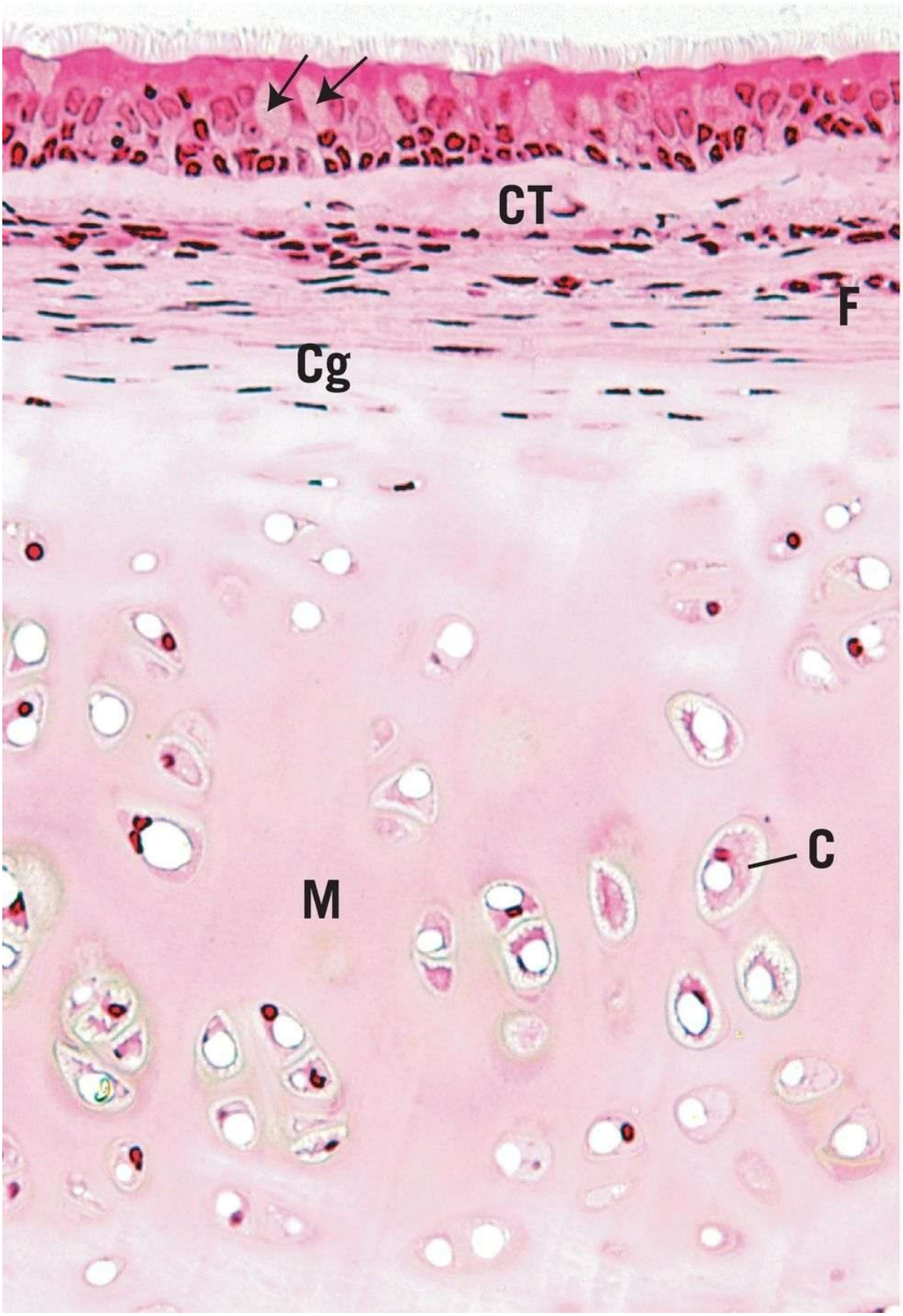
CT
F
Cg
C
M

FIGURE 4

PLATE 4-2 Elastic and Fibrocartilages

FIGURE 1 Elastic cartilage. Epiglottis. Human. Paraffin section. ×132.

Elastic cartilage, like hyaline cartilage, is enveloped by a **perichondrium** (P). **Chondrocytes** (C), which are housed in lacunae, have shrunk away from the walls, giving the appearance of empty spaces. Occasional lacunae display two chondrocytes (*asterisk*), indicative of interstitial growth. The matrix has a rich **elastic fiber** (E) component that gives elastic cartilage its characteristic appearance as well as contributing to its elasticity. The *boxed area* appears at a higher magnification in Figure 3.

FIGURE 2 Elastic cartilage. Epiglottis. Human. Paraffin section. ×270.

This higher magnification of the perichondrial region of Figure 1 displays the outer **fibrous** (F) and inner **chondrogenic** (CG) regions of the perichondrium. Note that the chondrocytes (*arrow*) immediately deep to the chondrogenic layer are more or less flattened and smaller than those deeper in the cartilage. Additionally, the amount and coarseness of the elastic fibers increase adjacent to the large cells.

FIGURE 3 Elastic cartilage. Epiglottis. Human. Paraffin section. ×540.

This is a high magnification of the *boxed area* in Figure 1. The **chondrocytes** (C) are large, oval to round cells with acentric **nuclei** (N). The cells accumulate lipids in their cytoplasm, often in the form of lipid droplets, thus imparting to the cell a “vacuolated” appearance. Note that the **elastic fibers** (E) mask the matrix in some areas and that the fibers are of various thicknesses, especially evident in

cross sections.

FIGURE 4 Fibrocartilage. Intervertebral disc. Human. Paraffin section. ×132.

The **chondrocytes** (C) of fibrocartilage are aligned in parallel rows, lying singly in individual lacunae. The nuclei of these chondrocytes are easily observed, whereas their cytoplasm is not as evident (*arrow*). The matrix contains thick bundles of **collagen** fibers (CF), which are arranged in a more or less regular fashion between the rows of cartilage cells. Unlike elastic and hyaline cartilages, fibrocartilage is not enveloped by a perichondrium.

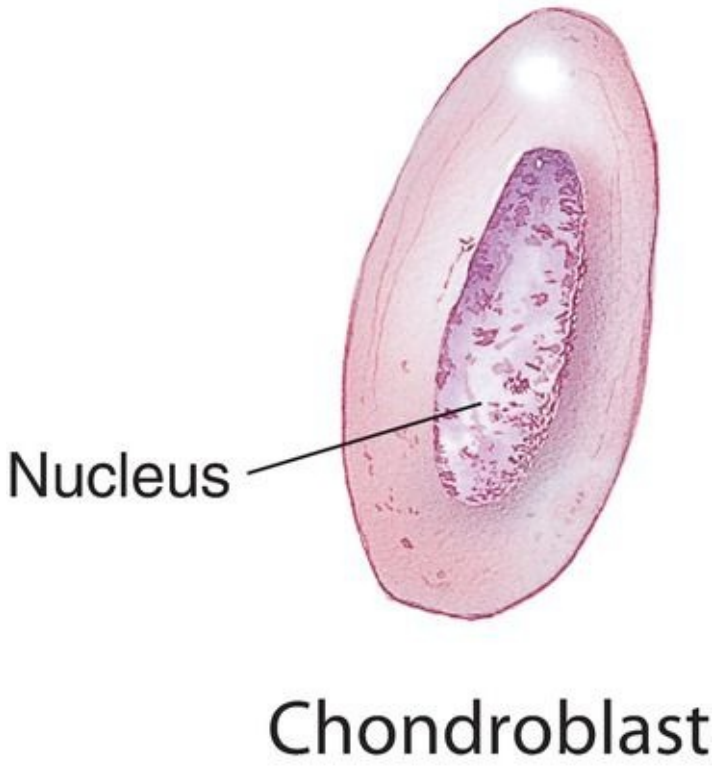

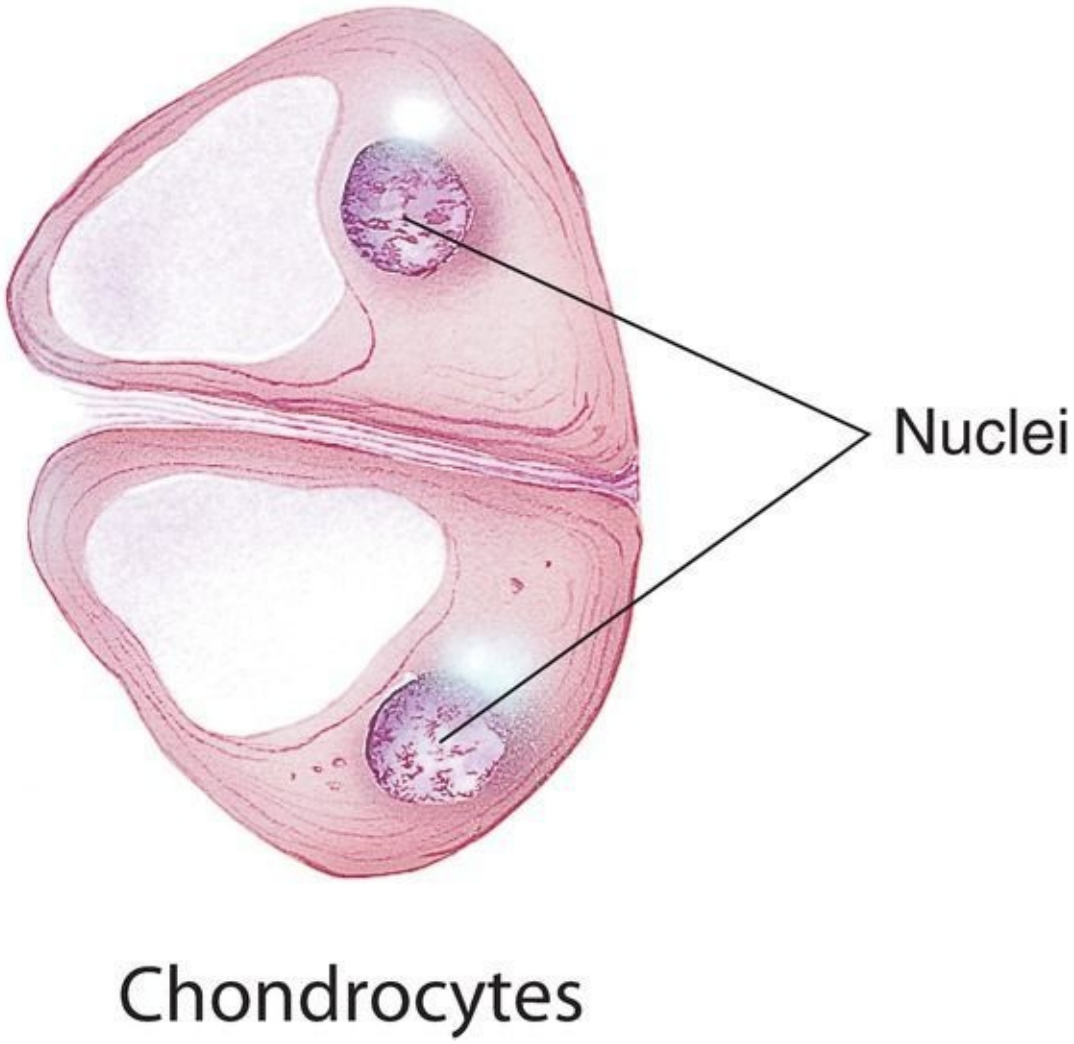

KEY					
C	chondrocyte	**E**	elastic fiber	**P**	perichondrium
CF	collagen fiber	**F**	fibrous perichondrium		
Cg	chondrogenic perichondrium	**N**	nucleus		

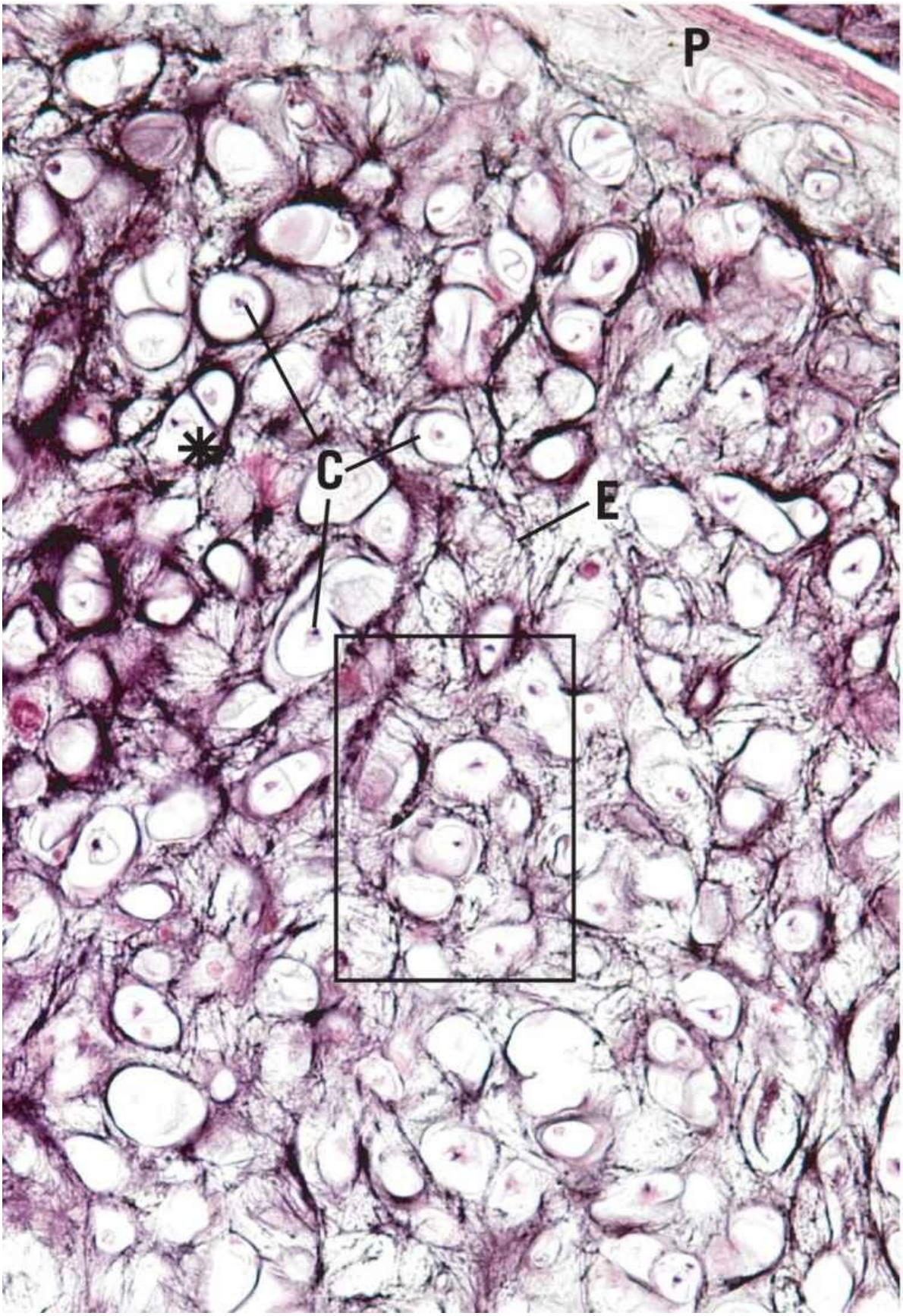
P
C
E

FIGURE 1

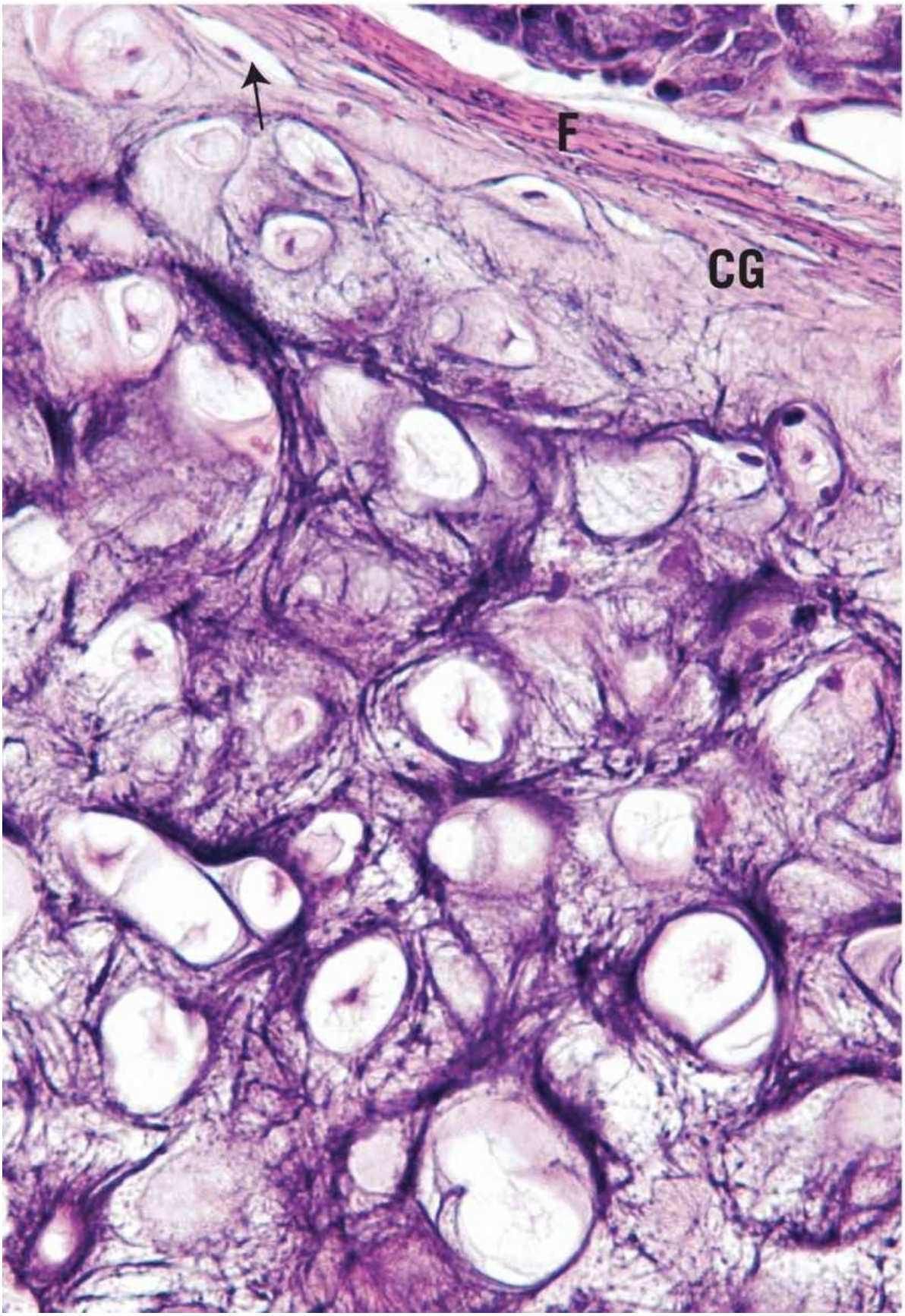
F
CG

FIGURE 2

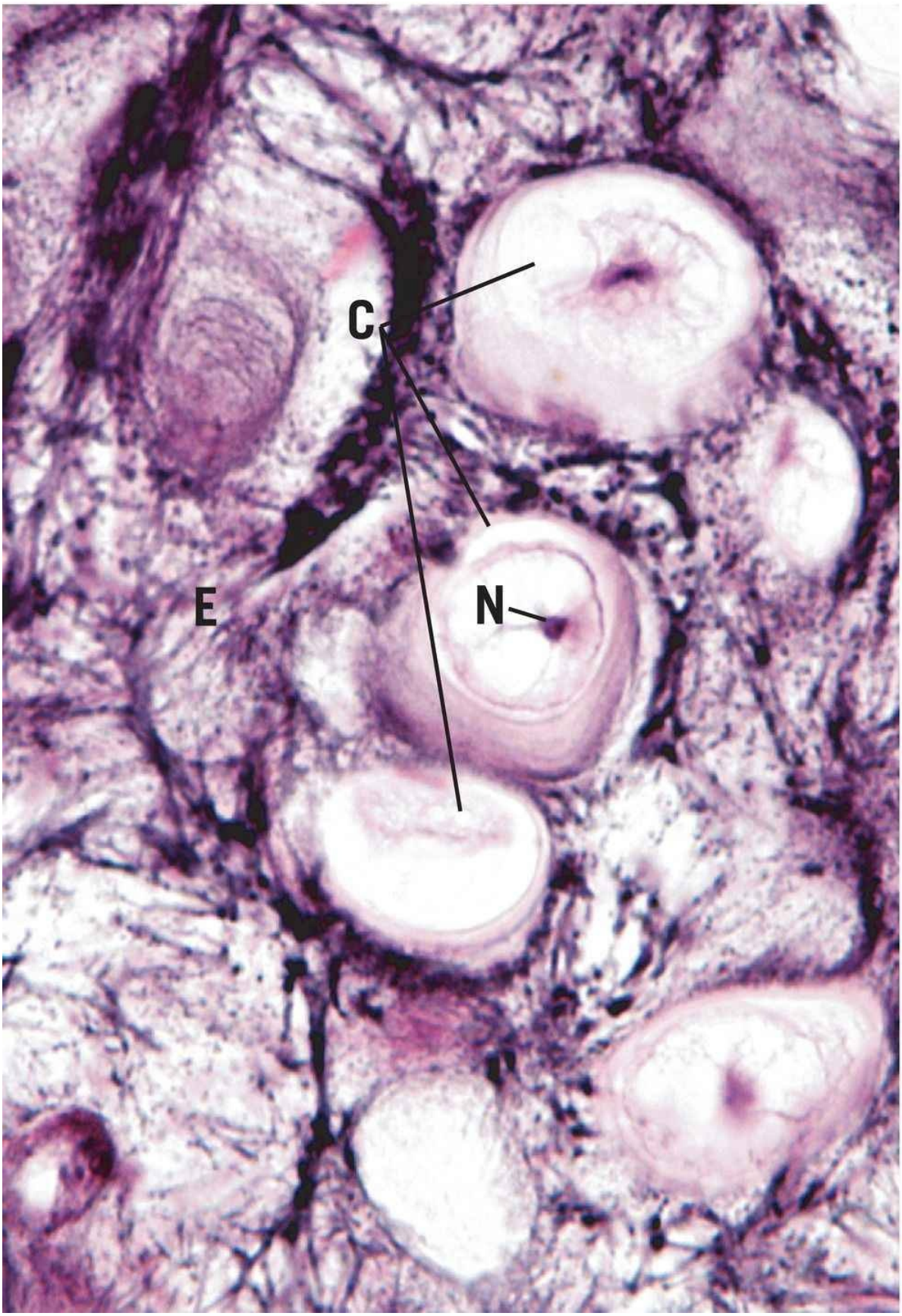
C
E
N

FIGURE 3

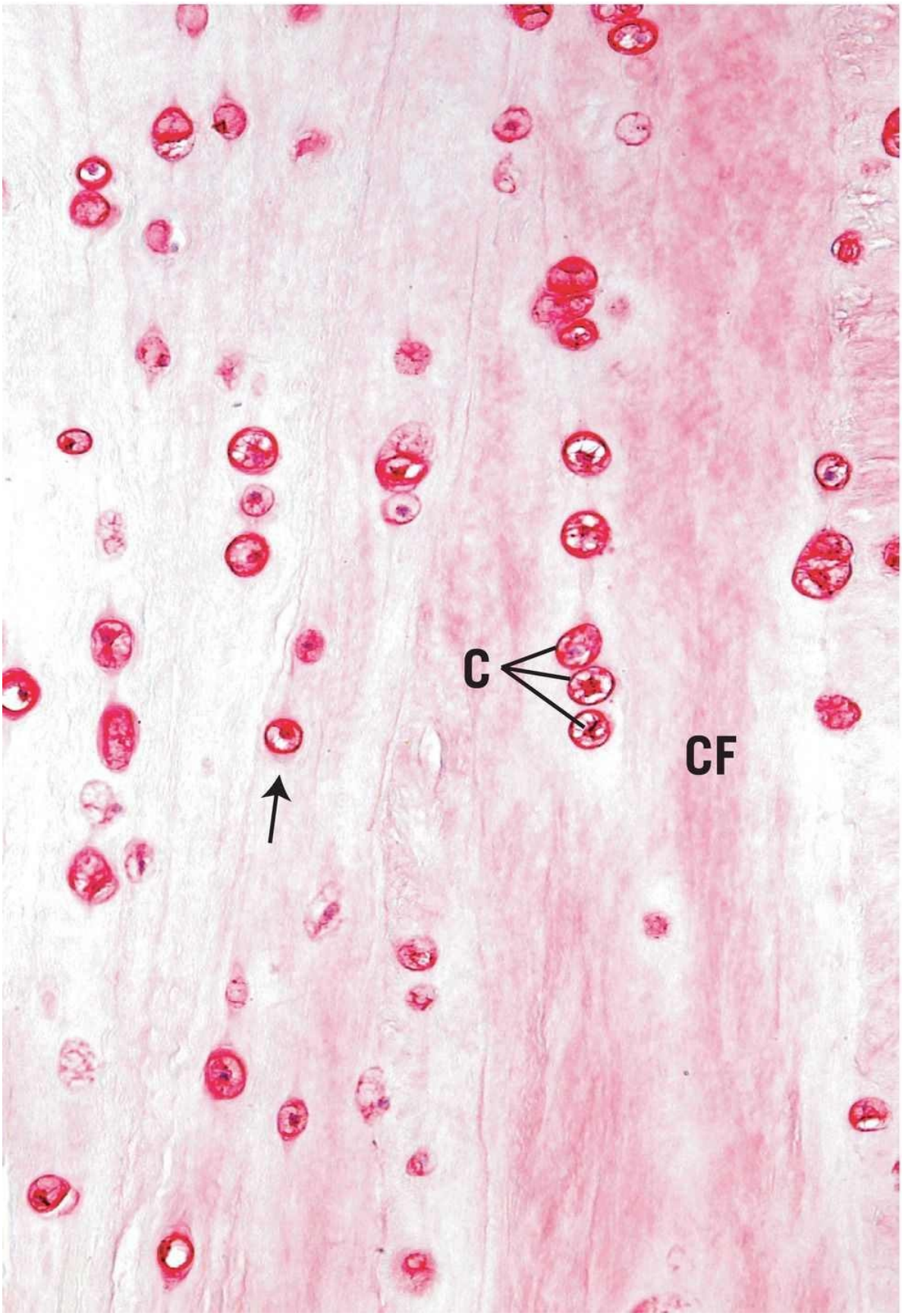
C
CF

FIGURE 4

PLATE 4-3 Compact Bone

FIGURE 1 Decalcified compact bone. Human. Paraffin section. ×132.

Cross section of decalcified bone, displaying **skeletal muscle** (SM) fibers that will insert a short distance from this site. The outer **fibrous periosteum** (FP) and the inner **osteogenic periosteum** (OP) are distinguishable due to the fibrous component of the former and the cellularity of the latter. Note the presence of the **inner circumferential** (IC) **lamellae**, **osteons** (Os), and interstitial lamellae (*asterisk*). Also observe the **marrow** (M) occupying the marrow cavity, as well as the endosteal lining (*arrow*).

FIGURE 2 Decalcified compact bone. Human. Paraffin section. ×132.

This is a cross section of decalcified compact bone, displaying **osteons** or **haversian canal systems** (Os) as well as **interstitial lamellae** (IL). Each osteon possesses a central **haversian canal** (HC), surrounded by several **lamellae** (L) of bone. The boundary of each osteon is visible and is referred to as a cementing line (*arrowheads*). Neighboring haversian canals are connected to each other by **Volkmann's canals** (VC), through which blood vessels of osteons are interconnected to each other.

FIGURE 3 Decalcified compact bone. Human. Paraffin section. ×540.

A small osteon is delineated by its surrounding cementing line (*arrowheads*). The lenticular-shaped **osteocytes** (Oc) occupy flattened spaces, known as lacunae. The lacunae are lined by uncalcified osteoid matrix. *Inset*. **Decalcified compact bone. Human. Paraffin section. ×540.** A haversian canal of an osteon

is shown to contain a small **blood vessel** (BV) supported by slender connective tissue elements. The canal is lined by flattened **osteoblasts** (Ob) and, perhaps, **osteogenic cells** (Op).

FIGURE 4 Undecalcified ground compact bone. x.s. Human. Paraffin section. ×132.

This specimen was treated with India ink to accentuate some of the salient features of compact bone. The **haversian canals** (HC) as well as the lacunae (*arrows*) appear black in the figure. Note the connection between two osteons at top center, known as **Volkmann's canal** (VC). The canaliculi appear as fine, narrow lines leading to the haversian canal as they anastomose with each other and with lacunae of other osteocytes of the same osteon.

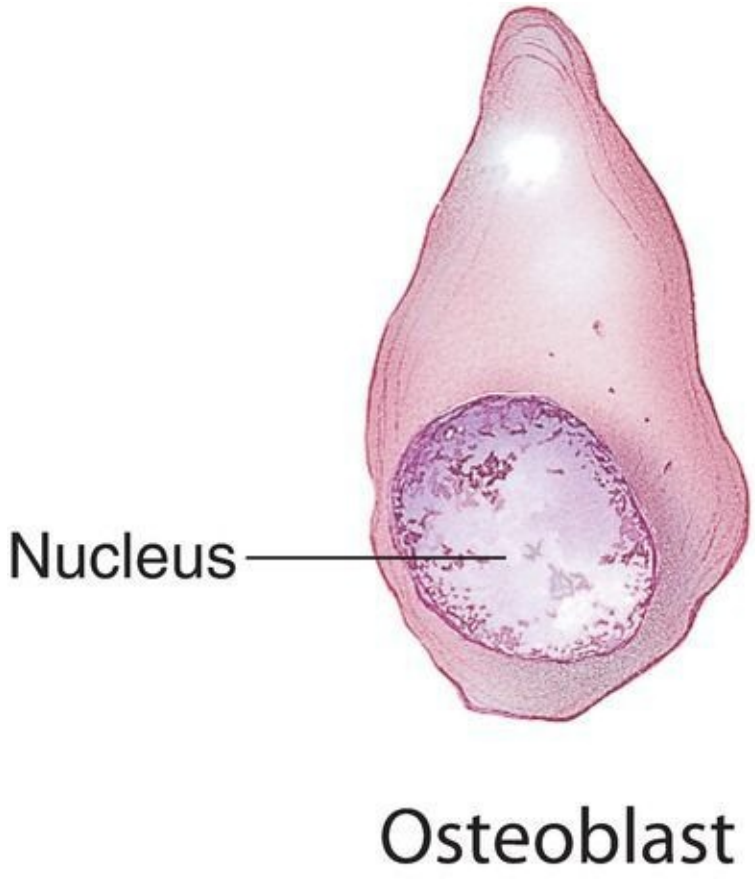

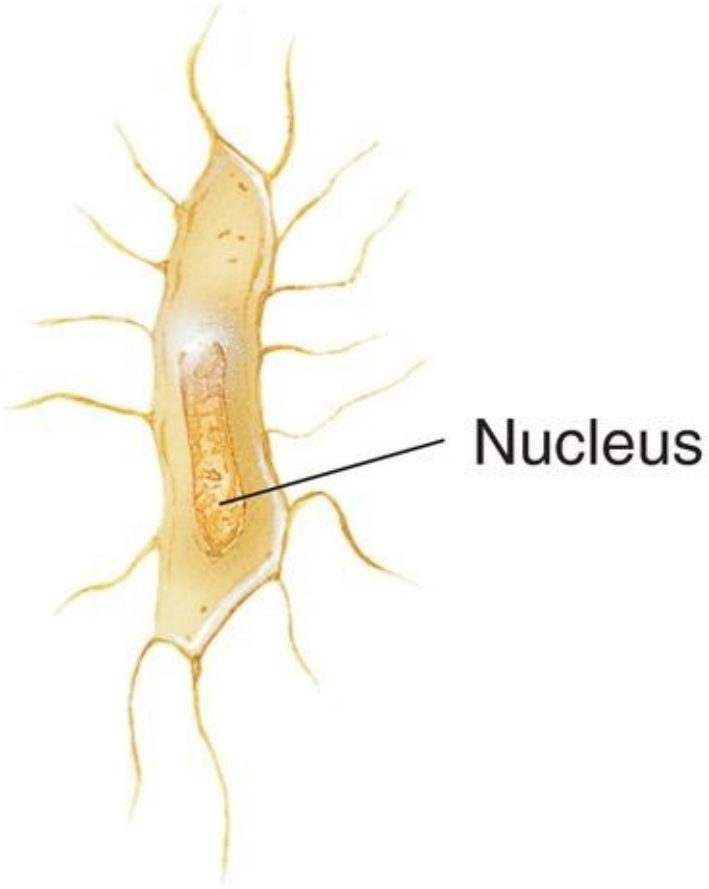

Osteocyte

KEY					
BV	blood vessel	**IL**	interstitial lamella	**Op**	osteogenic cell
FP	fibrous periosteum	**L**	lamella	**OP**	osteogenic periosteum
HC	haversian canal	**M**	marrow	**Os**	osteon
IC	inner circumferential lamella	**Ob**	osteoblast	**SM**	skeletal muscle fiber
		Oc	osteocyte	**VC**	Volkmann's canal

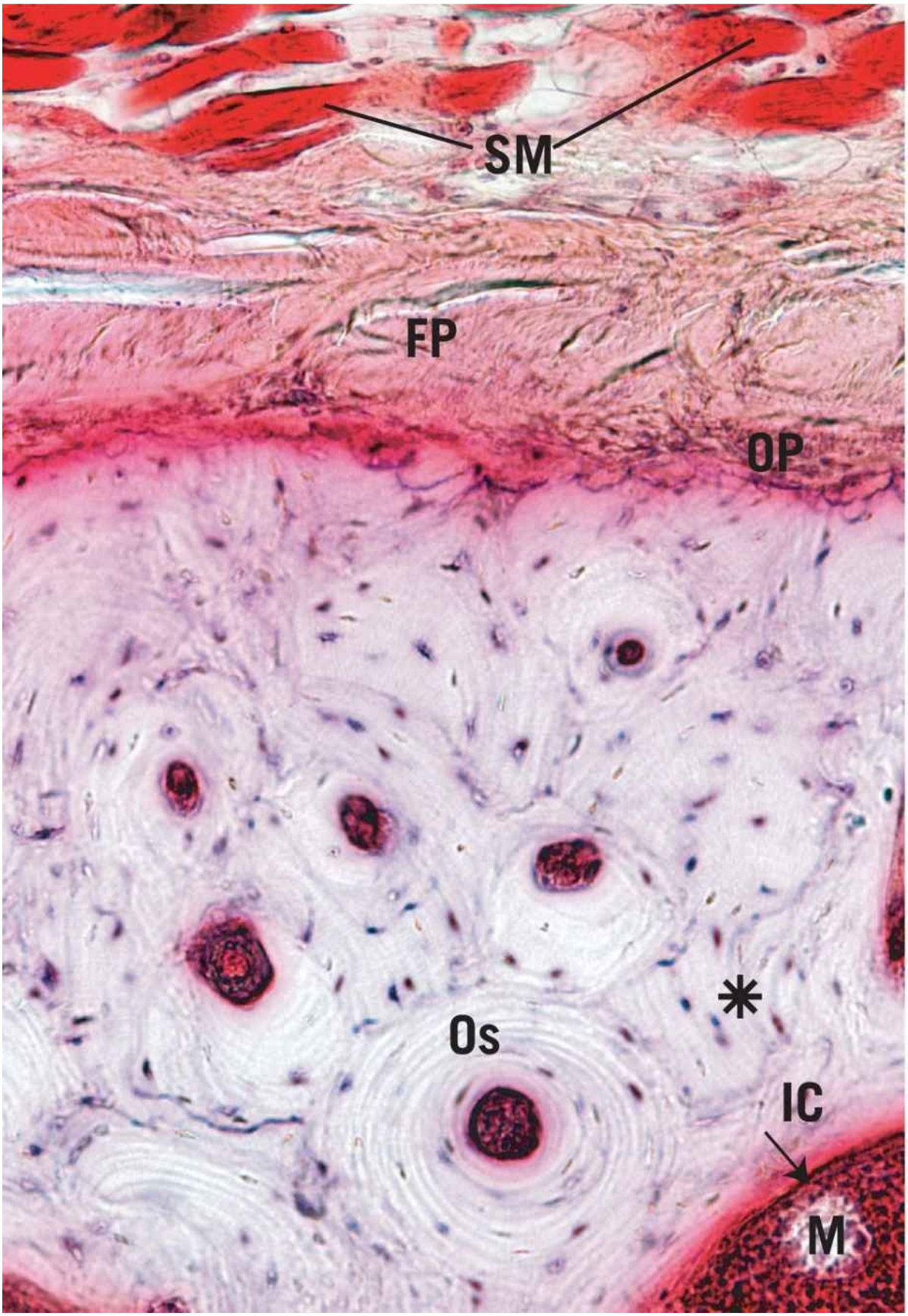
SM
FP
OP
Os
*
IC
M

FIGURE 1

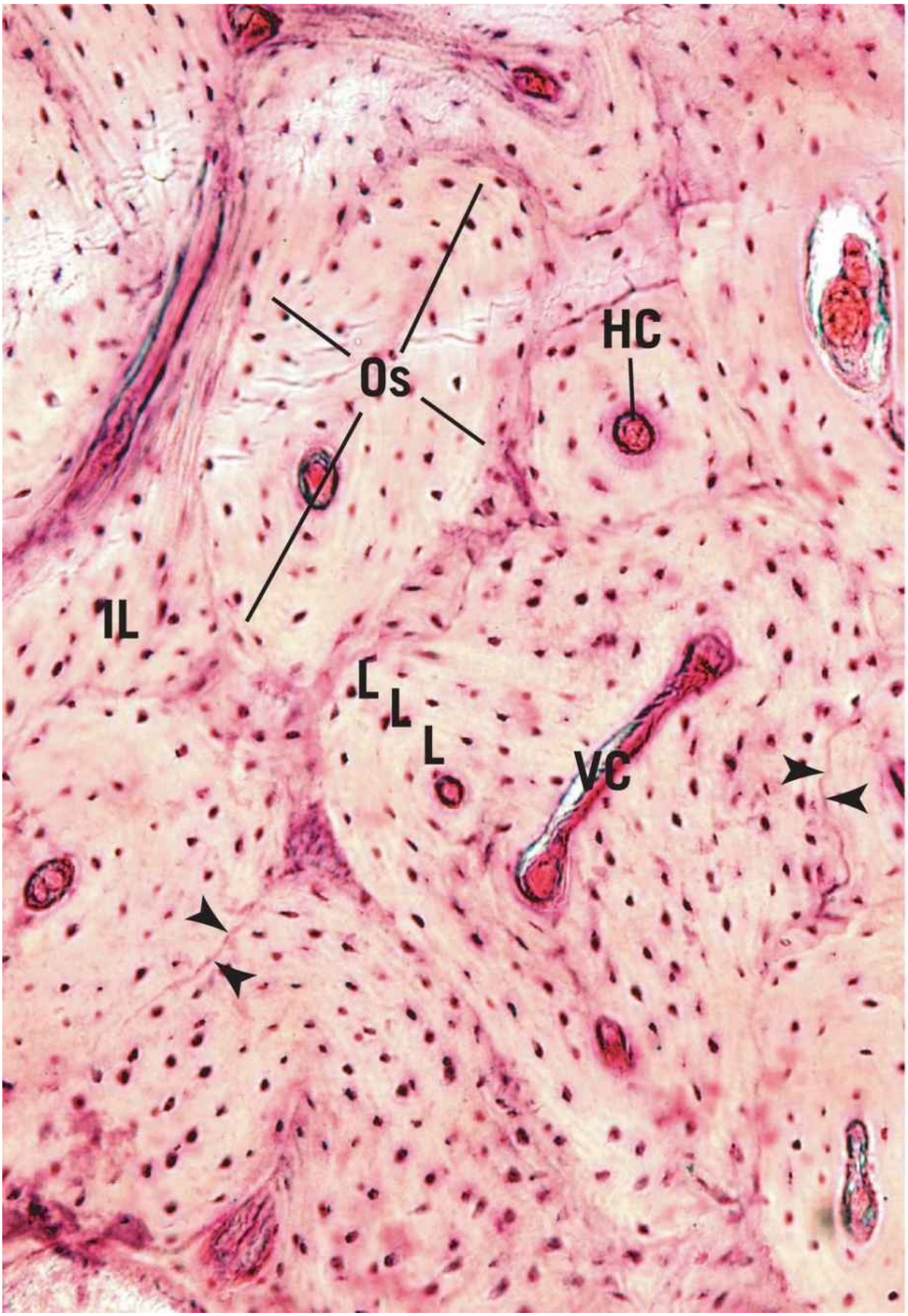
Os
HC
TL
L
L
L
VC

FIGURE 2

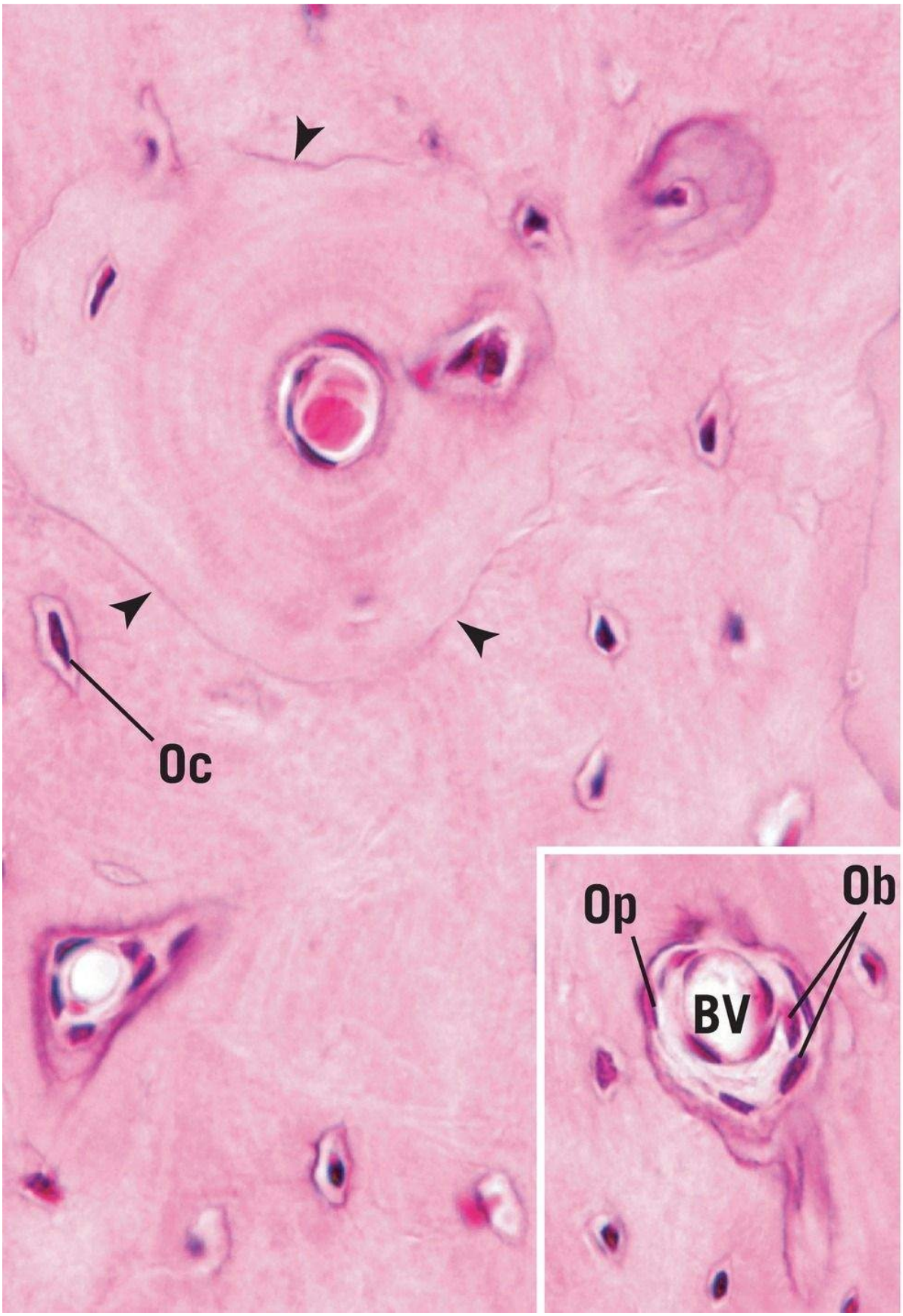
Oc
Op
Ob
BV

FIGURE 3

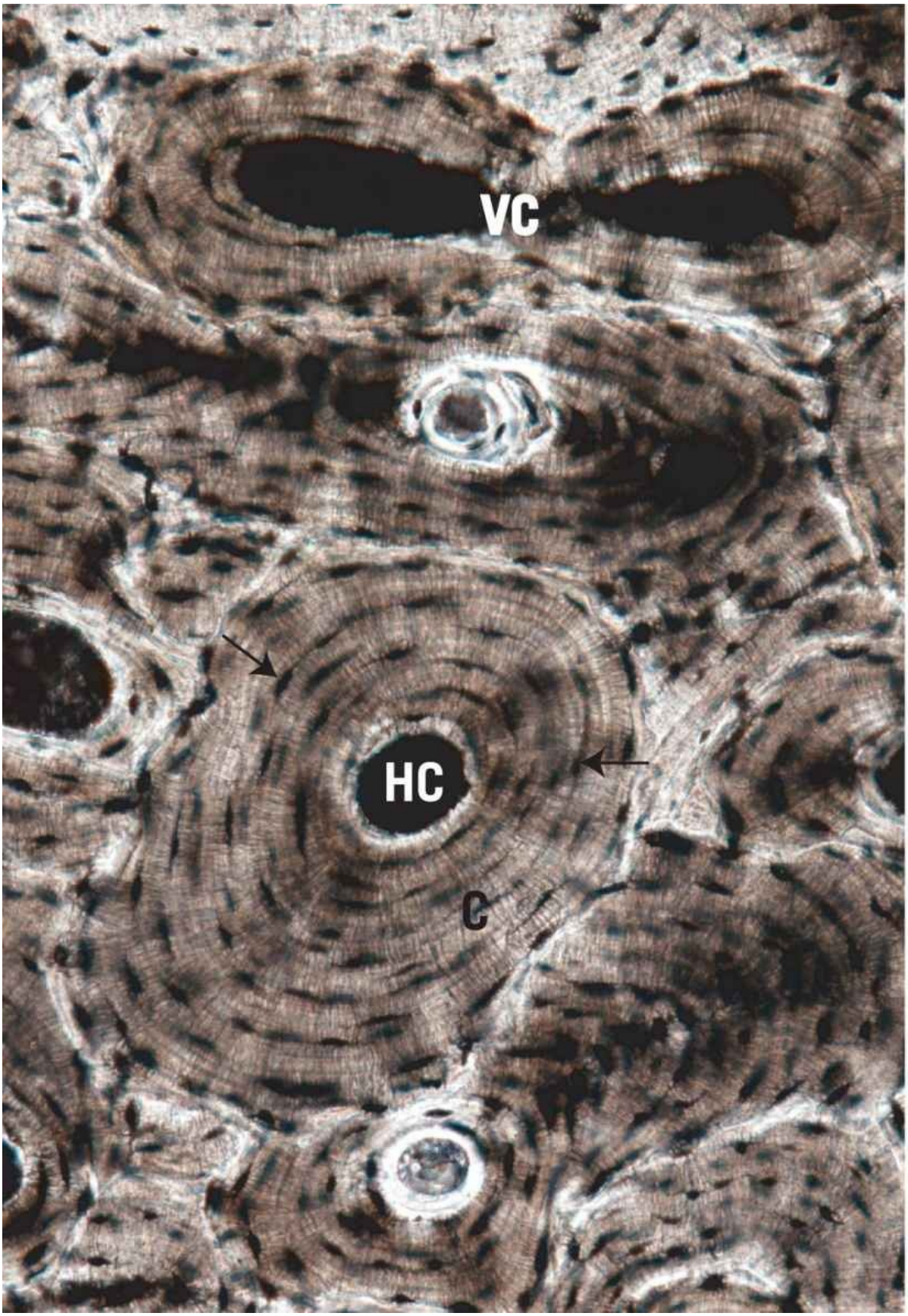
VC
HC
C

FIGURE 4

PLATE 4-4 Compact Bone and Intramembranous Ossification

FIGURE 1 Undecalcified ground bone. x.s. Human. Paraffin section. ×270.

This transverse section of an osteon clearly displays the **lamellae** (L) of bone surrounding the **haversian canal** (HC). The cementing line acts to delineate the periphery of the osteon. Note that the **canaliculi** (C) arising from the peripheral-most lacunae usually do not extend toward other osteons. Instead, they lead toward the haversian canal. Canaliculi, which appear to anastomose with each other and with lacunae, house long osteocytic processes in the living bone.

FIGURE 2 Intramembranous ossification. Pig skull. Paraffin section. ×132.

The anastomosing **trabeculae** (T) of forming bone appear darkly stained in a background of **embryonic connective tissue** (ECT). Observe that this connective tissue is highly vascular and that the bony trabeculae are forming primitive **osteons** (Os) surrounding large, primitive **haversian canals** (HC), whose center is occupied by **blood vessels** (BV). Observe that the **osteocytes** (Oc) are arranged somewhat haphazardly. Every trabecula is covered by **osteoblasts** (Ob).

FIGURE 3 Intramembranous ossification. Pig skull. Paraffin section. ×270.

This photomicrograph of intramembranous ossification is taken from the periphery of the bone-forming region. Note the developing **periosteum** (P) in the upper right-hand corner. Just deep to this primitive periosteum, **osteoblasts** (Ob) are differentiating and are elaborating **osteoid** (Ot), as yet uncalcified bone matrix. As the osteoblasts surround themselves with bone matrix, they become

trapped in their lacunae and are known as **osteocytes** (Oc). These osteocytes are more numerous, larger, and more ovoid than those of mature bone, and the organization of the collagen fibers of the bony matrix is less precise than that of mature bone. Hence, this bone is referred to as immature (primary) bone, and it will be replaced by mature bone later in life.

FIGURE 4 Intramembranous ossification. Pig skull. Paraffin section. ×540.

This photomicrograph is taken from an area similar to those of Figures 2 and 3. This trabecula demonstrates several points, namely, that **osteoblasts** (Ob) cover the entire surface and that **osteoid** (Ot) is interposed between calcified bone and the cells of bone and appears lighter in color. Additionally, note that the osteoblast marked with the *asterisk* is apparently trapping itself in the matrix it is elaborating. Finally, note the large, multinuclear cells, **osteoclasts** (Ocl), which are in the process of resorbing bone. The activity of these large cells results in the formation of Howship's lacunae (*arrowheads*), which are shallow depressions on the bone surface. The interactions between osteoclasts and osteoblasts are very finely regulated in the normal formation and remodeling of bone.

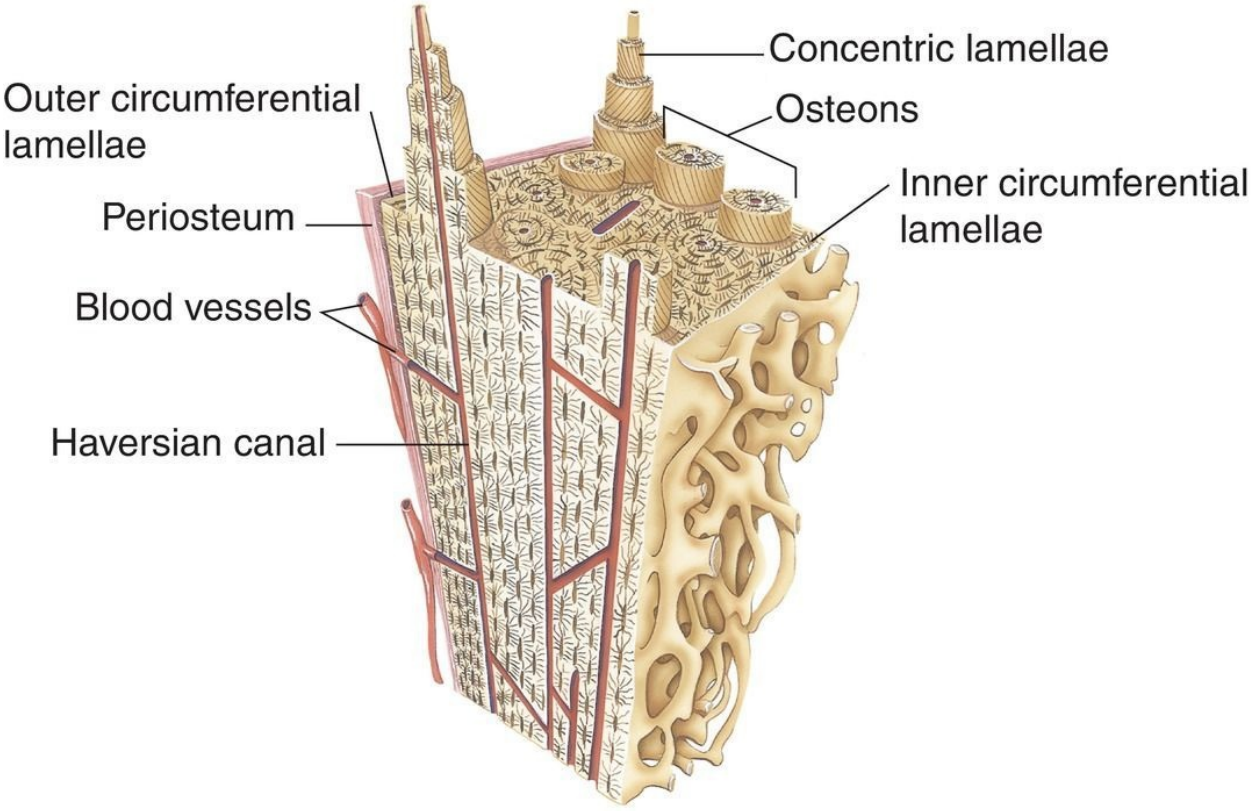

Compact bone

KEY

BV	blood vessel	**L**	lamella	**Ot**	osteoid
C	canaliculus	**Ob**	osteoblast	**P**	periosteum
ECT	embryonic connective tissue	**Oc**	osteocyte	**T**	trabecula
		Ocl	osteoclast		
HC	haversian canal	**Os**	osteon		

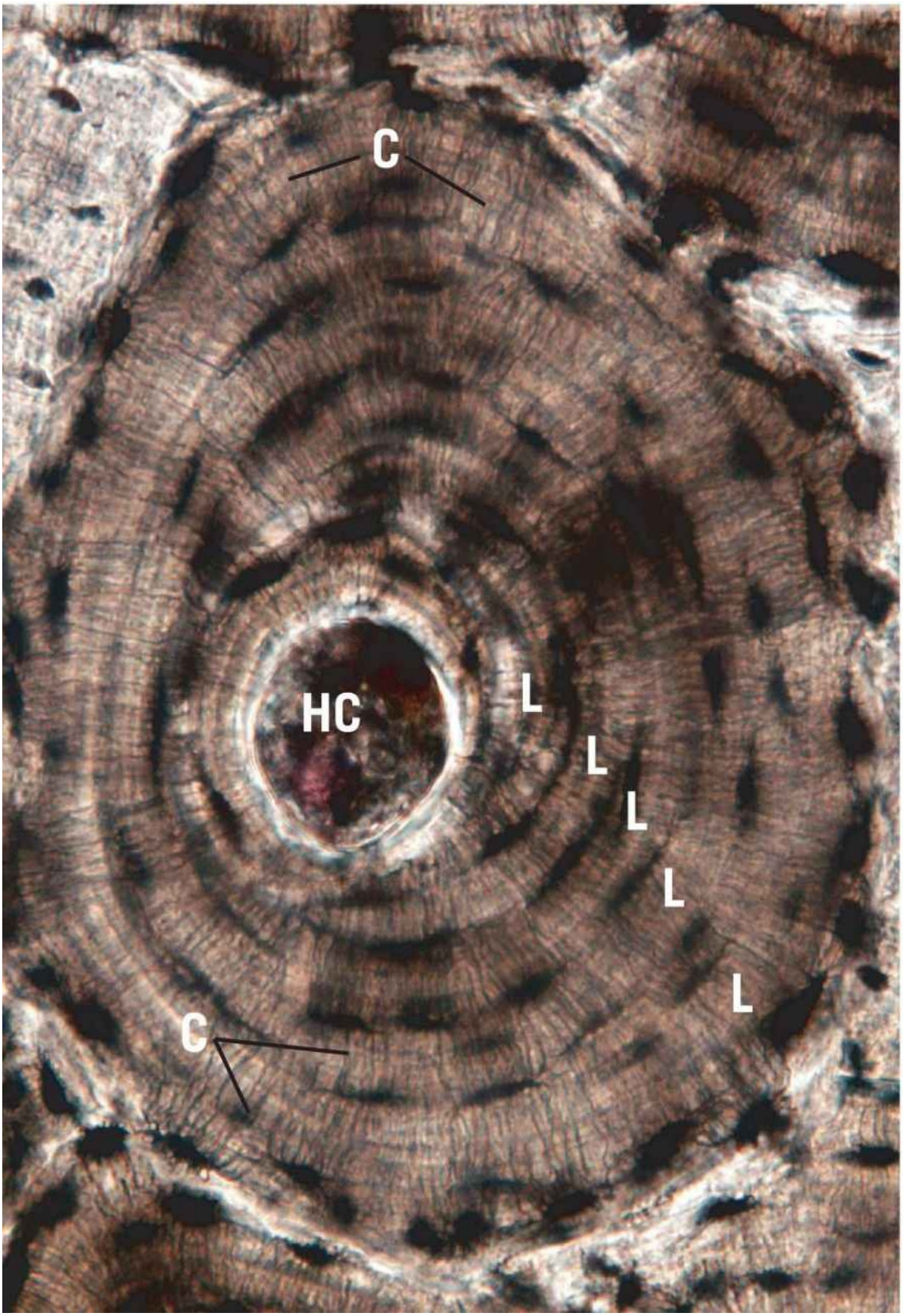
C
HC
L
L
L
L
L
C

FIGURE 1

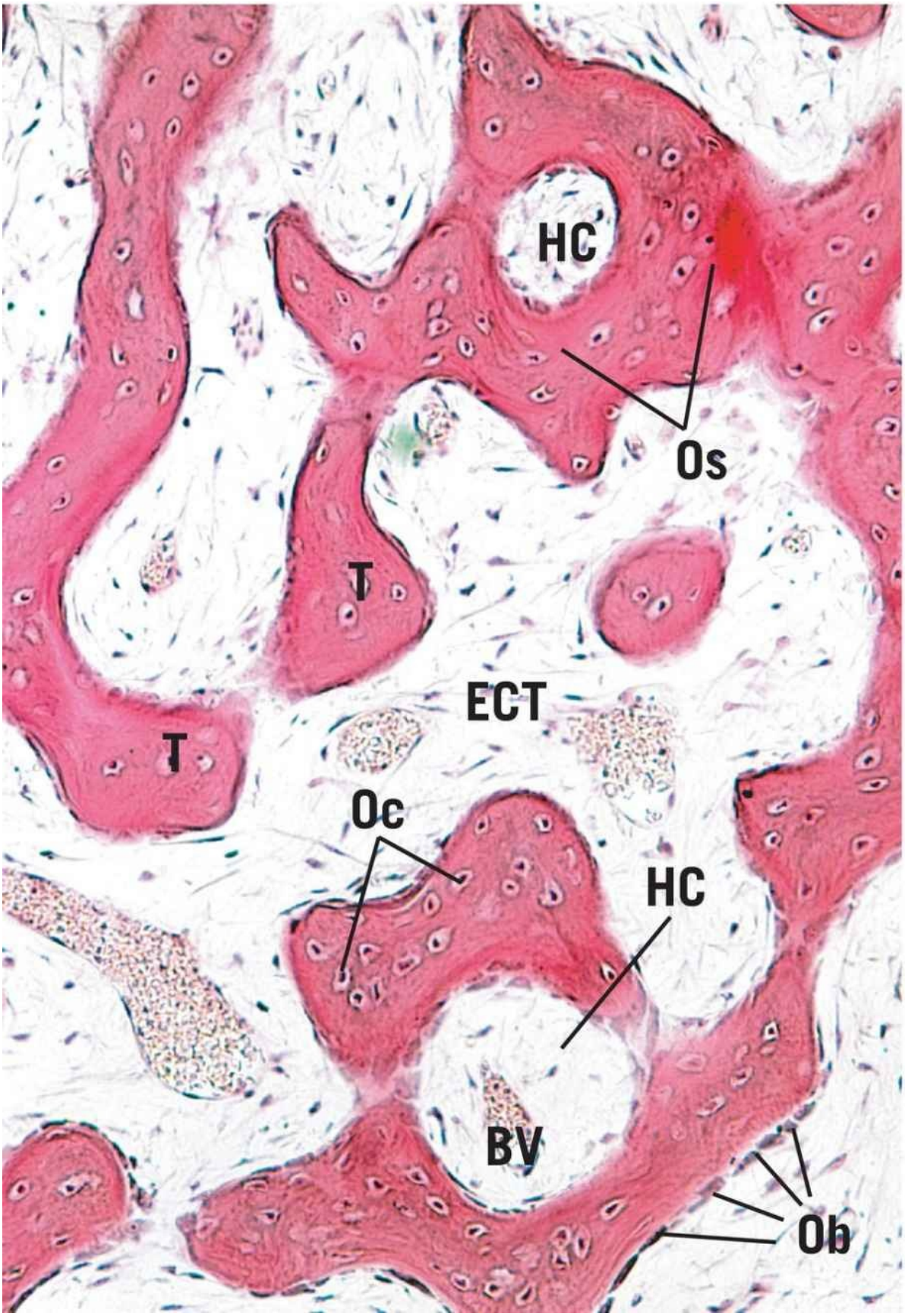
HC
Os
T
ECT
T
Oc
HC
BV
Ob

FIGURE 2

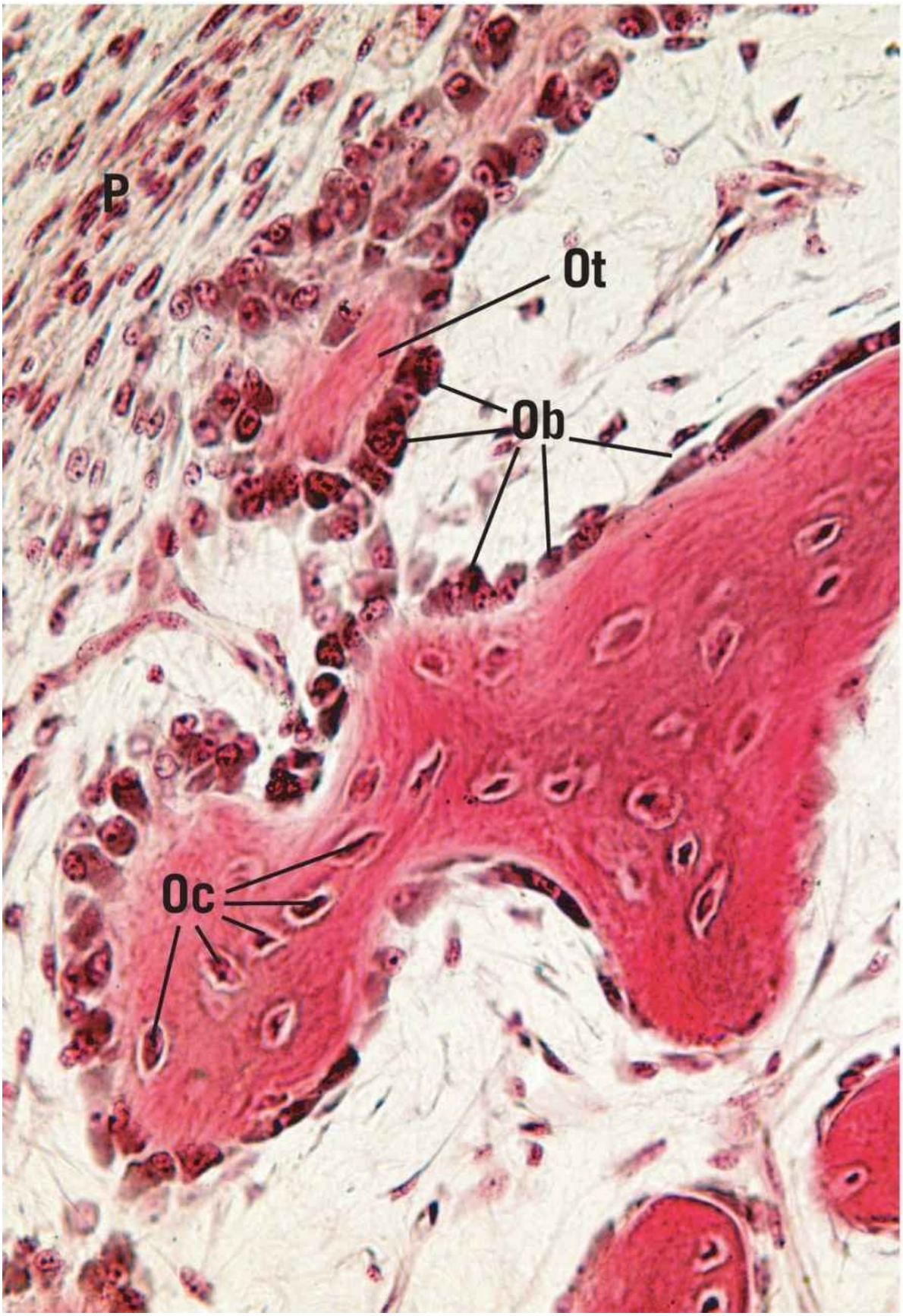
P
Ot
Ob
Oc

FIGURE 3

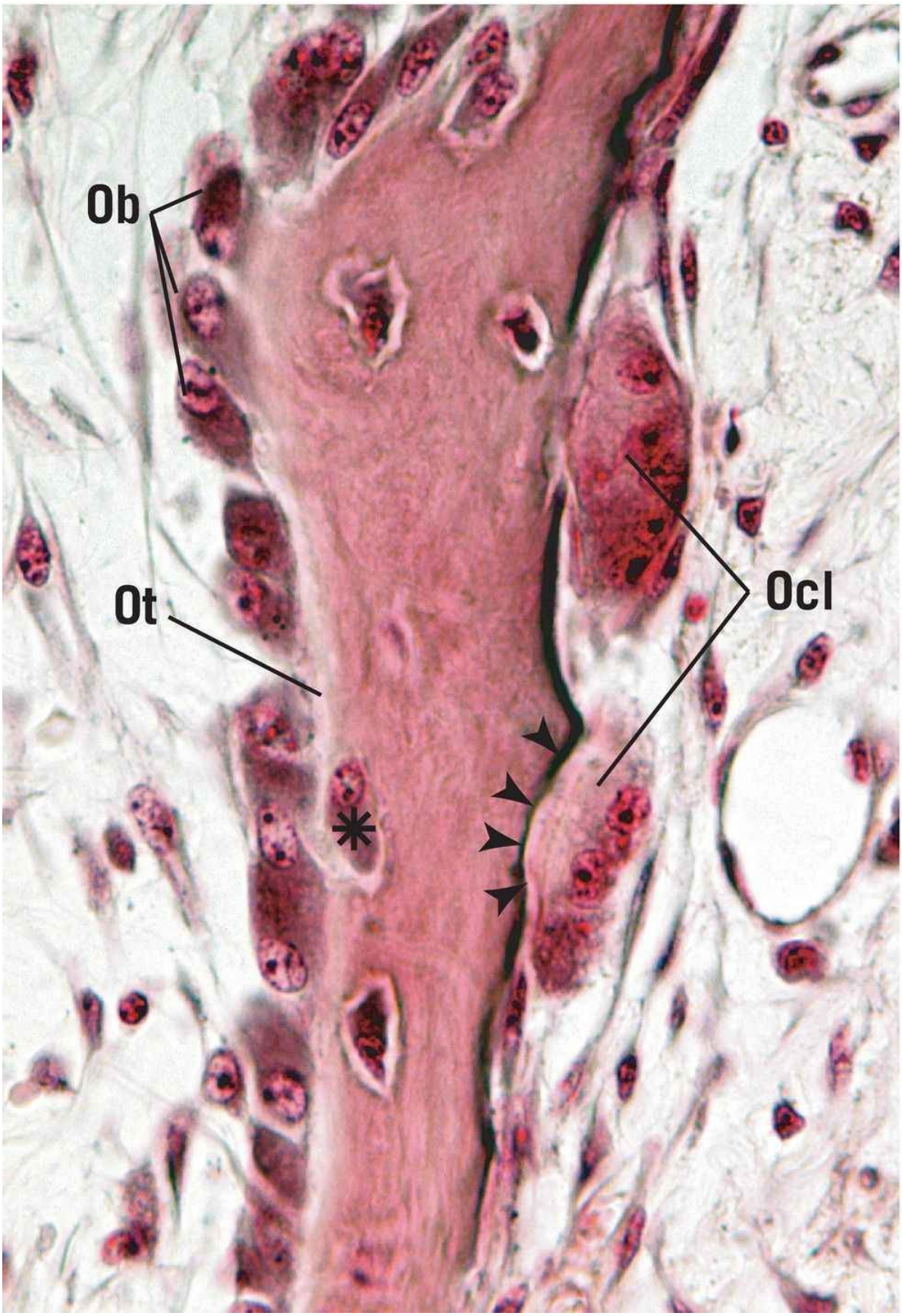
Ob
Ot
Ocl

FIGURE 4

PLATE 4-5 Endochondral Ossification

FIGURE 1 Epiphyseal ossification center. Monkey. Paraffin section. ×14.

Most long bones are formed by the endochondral method of ossification, which involves the replacement of a cartilage model by bone. In this low-power photomicrograph, the **diaphysis** (D) of the lower phalanx has been replaced by bone, and the medullary cavity is filled with **marrow** (M). The **epiphysis** (E) of the same phalanx is undergoing ossification and is the **secondary center of ossification** (2°), thereby establishing the **epiphyseal plate** (ED). The **trabeculae** (T) are clearly evident on the diaphyseal side of the epiphyseal plate.

FIGURE 2 Endochondral ossification. l.s. Monkey. Paraffin section. ×14.

Much of the cartilage has been replaced in the diaphysis of this forming bone. Note the numerous **trabeculae** (T) and the developing **bone marrow** (M) of the medullary cavity. Ossification is advancing toward the **epiphysis** (E), in which the secondary center of ossification has not yet appeared. Observe the **periosteum** (P), which appears as a definite line between the subperiosteal bone collar and the surrounding connective tissue. The *boxed area* is represented in Figure 3.

FIGURE 3 Endochondral ossification. Monkey. Paraffin section. ×132.

This montage is a higher magnification of the *boxed area* of Figure 2. The region where the periosteum and perichondrium meet is evident (*arrowheads*). Deep to the periosteum is the **subperiosteal bone collar** (BC), which was formed via intramembranous ossification. Endochondral ossification is evident within the

cartilage template. Starting at the top of the montage, note how the chondrocytes are lined up in long columns (*arrows*), indicative of their intense mitotic activity at the future epiphyseal plate region. In the epiphyseal plate, this will be the **zone of cell proliferation** (ZP). The chondrocytes increase in size in the **zone of cell maturation and hypertrophy** (ZH) and resorb some of their lacunar walls, enlarging them to such an extent that some of the lacunae become confluent. The chondrocytes die in the **zone of calcifying cartilage** (ZC). The presumptive medullary cavity is being populated by bone marrow, osteoclastic and osteogenic cells, and blood vessels. The osteogenic cells are actively differentiating into osteoblasts, which are elaborating bone on the calcified walls of the confluent lacunae. At the bottom of the photomicrograph, observe the bone-covered trabeculae of calcified cartilage (*asterisks*).

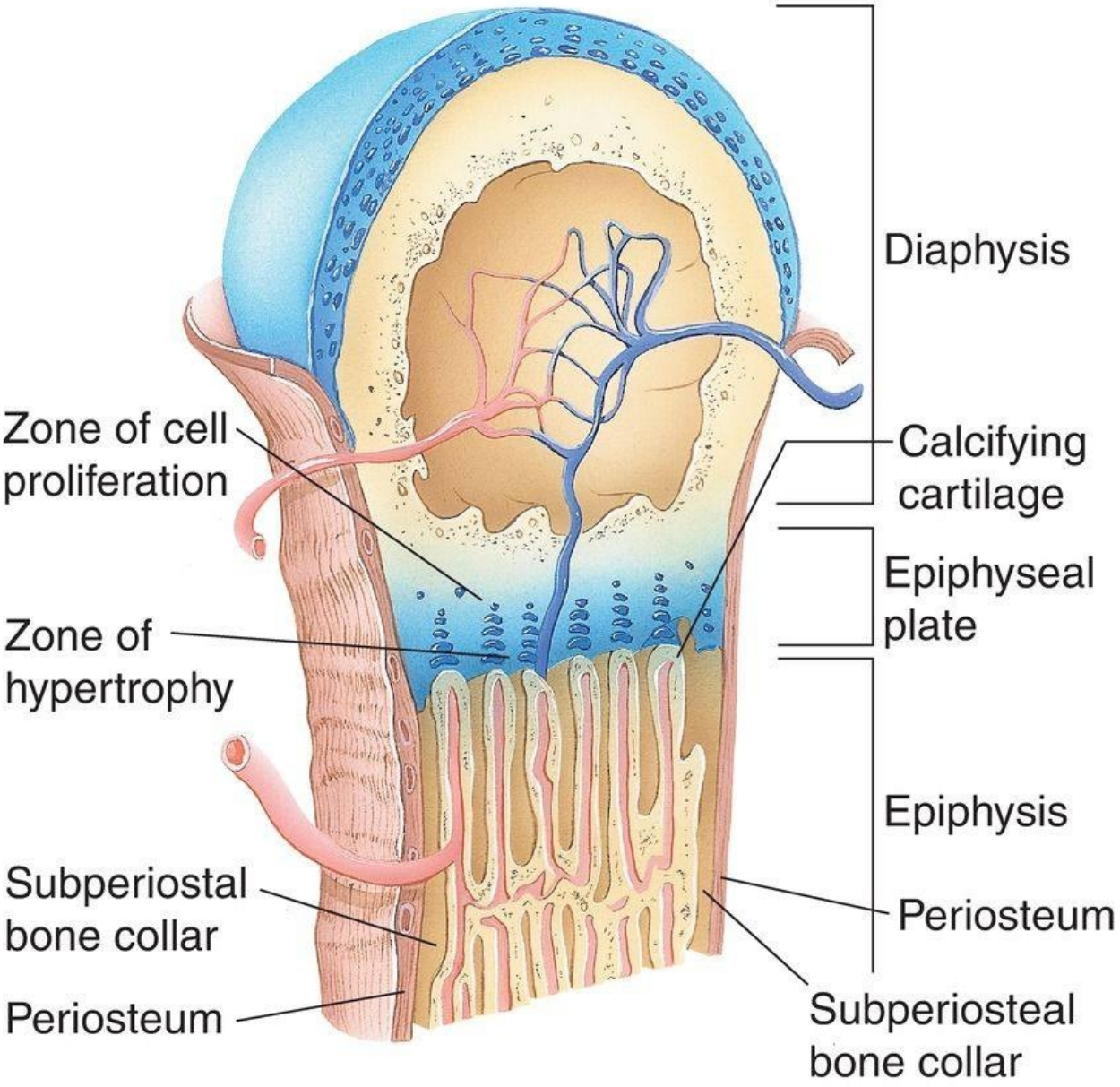

Endochondral bone formation

KEY

BC	subperiosteal bone collar	**2°**	secondary center of ossification	**ZH**	zone of cell maturation and hypertrophy
D	diaphysis	**T**	trabecula	**ZP**	zone of proliferation
E	epiphysis	**ZC**	zone of calcifying cartilage		
ED	epiphyseal plate				
M	marrow				
P	periosteum				

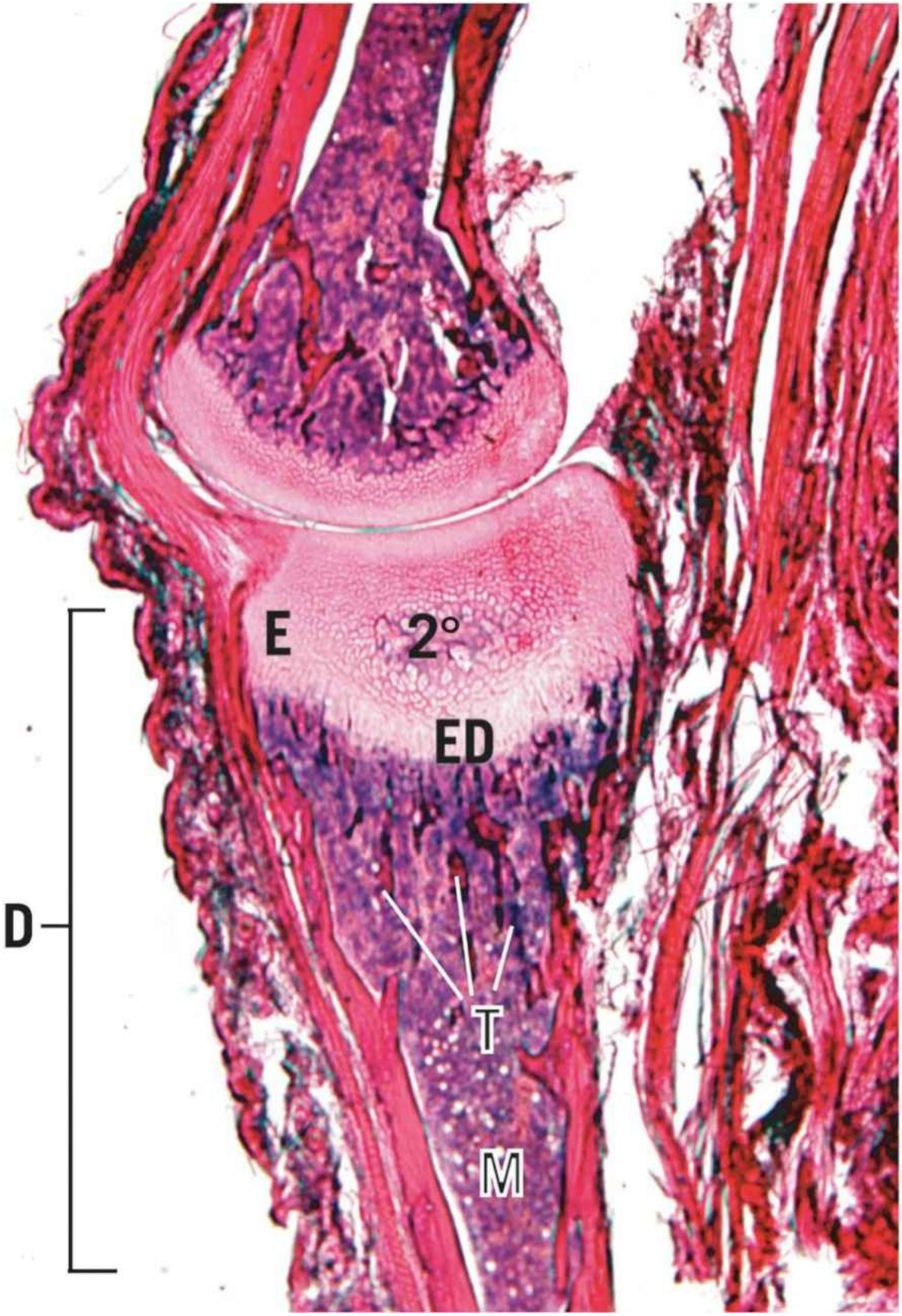
E
2°
ED
D
T
M

FIGURE 1

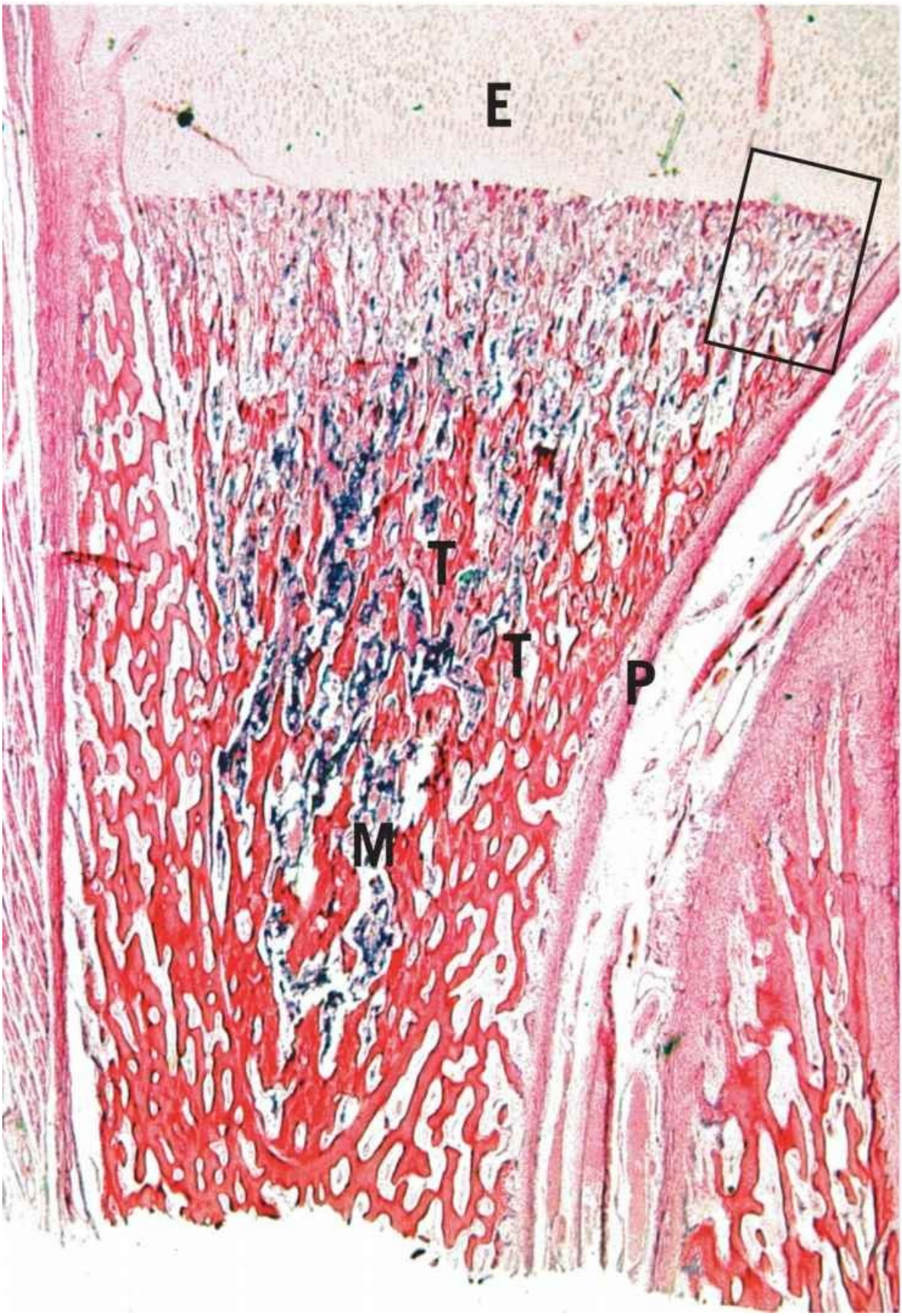
E
T
T
P
M

FIGURE 2

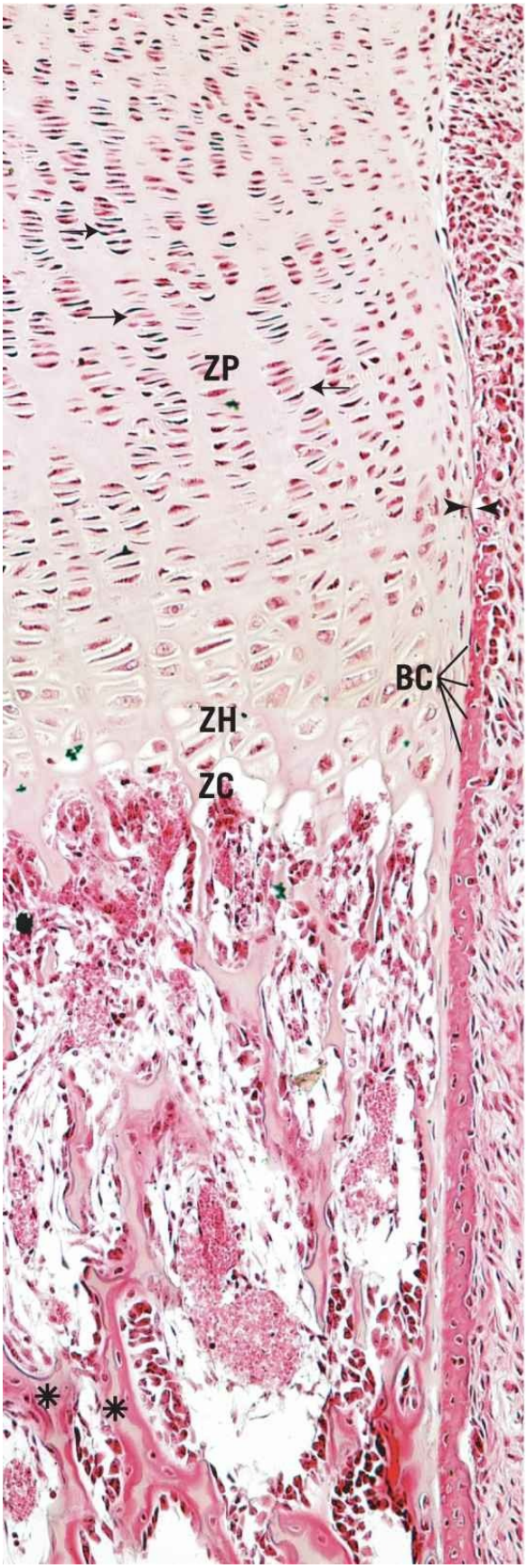
ZP
BC
ZH
ZC

FIGURE 3

PLATE 4-6 Endochondral Ossification

FIGURE 1 Endochondral ossification. Monkey. Paraffin section. ×132.

This photomicrograph is a higher magnification of a region of Plate 4-5, Figure 3. Observe the multinucleated osteoclast (*arrowheads*) resorbing the bone-covered trabeculae of calcified cartilage. The **subperiosteal bone collar** (BC) and the **periosteum** (P) are clearly evident, as is the junction between the bone collar and the cartilage (*arrows*). The medullary cavity is being established and is populated by **blood vessels** (BV), osteogenic cells, osteoblasts, and hematopoietic cells.

FIGURE 2 Endochondral ossification. Monkey. Paraffin section. ×270.

This photomicrograph is a higher magnification of the *boxed area* in Figure 1. Note that the trabeculae of calcified cartilage are covered by a thin layer of bone. The darker staining bone (*arrow*) contains osteocytes, whereas the lighter staining **calcified cartilage** (CC) is acellular, since the chondrocytes of this region have died, leaving behind empty lacunae that are confluent with each other. Observe that **osteoblasts** (Ob) line the trabecular complexes and that they are separated from the calcified bone by thin intervening **osteoid** (Ot). As the subperiosteal bone collar increases in thickness, the trabeculae of bone-covered calcified cartilage will be resorbed so that the cartilage template will be replaced by bone. The only cartilage that will remain will be the epiphyseal plate and the articular covering of the epiphysis.

FIGURE 3 Endochondral ossification. x.s. Monkey. Paraffin section. ×196.

A cross section of the region of endochondral ossification presents many round spaces in calcified cartilage that are lined with bone (*asterisks*). These spaces represent confluent lacunae in the cartilage template, where the chondrocytes have hypertrophied and died. Subsequently, the cartilage calcified and the invading osteogenic cells have differentiated into osteoblasts (*arrowheads*) and lined the calcified cartilage with bone. Since neighboring spaces were separated from each other by calcified cartilage walls, bone was elaborated on the sides of the walls. Therefore, these trabeculae, which in longitudinal section appear to be stalactite-like structures of bone with a calcified cartilaginous core, are, in fact, spaces in the cartilage template that are lined with bone. The walls between the spaces are the remnants of cartilage between lacunae that became calcified and form the substructure upon which bone was elaborated. Observe the forming **medullary cavity** (MC), housing **blood vessels** (BV), **hematopoietic tissue** (HT), osteogenic cells, and osteoblasts (*arrowheads*). The **subperiosteal bone collar** (BC) is evident and is covered by a **periosteum**, whose two layers, **fibrous** (FP) and **osteogenic** (Og), are clearly discernible.

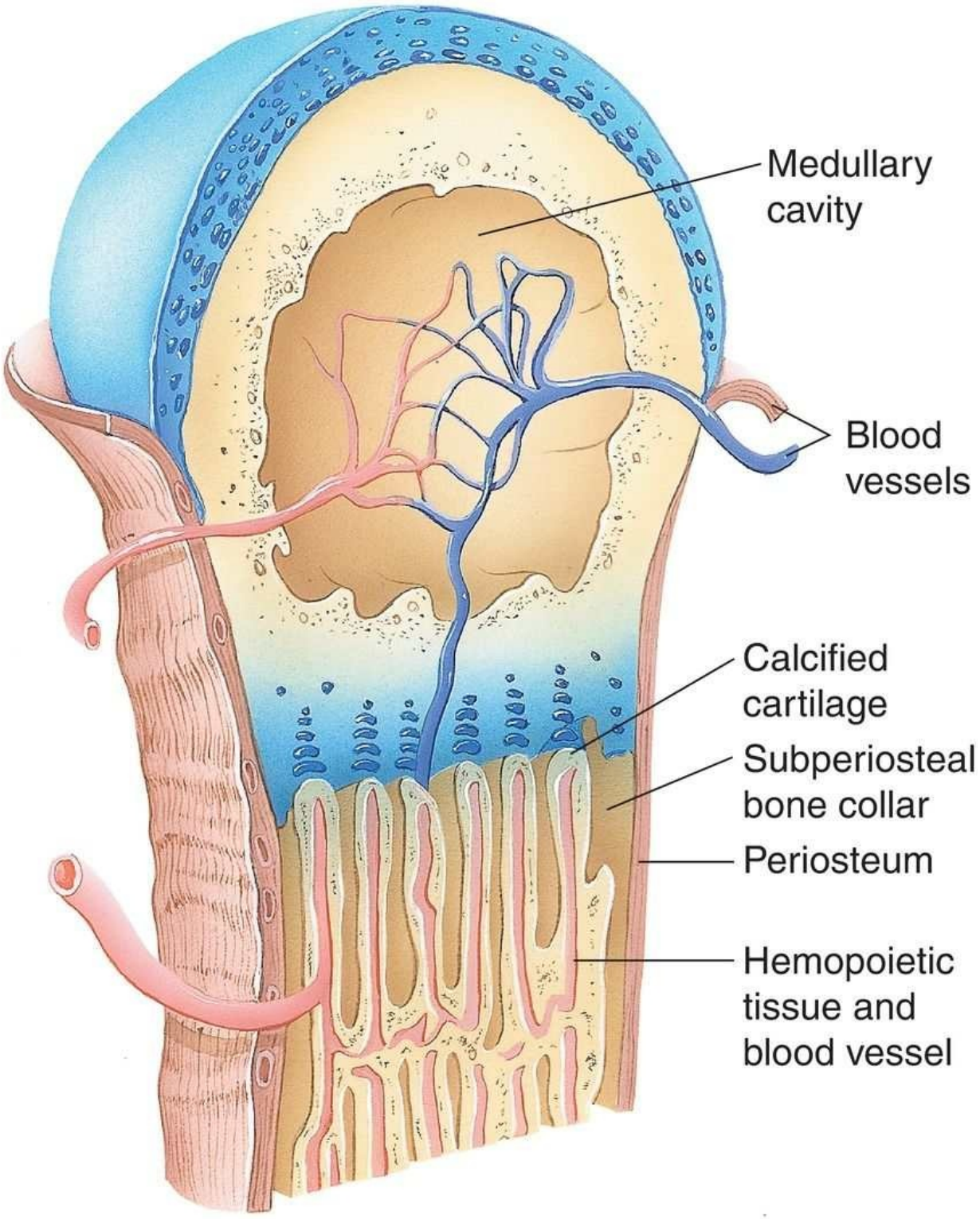

Endochondral bone formation

KEY

BC	subperiosteal bone collar	**HT**	hematopoietic tissue	**Ot**	osteoid
BV	blood vessel	**MC**	medullary cavity	**P**	periosteum
CC	calcified cartilage	**Ob**	osteoblast		
FP	fibrous periosteum	**Og**	osteogenic periosteum		

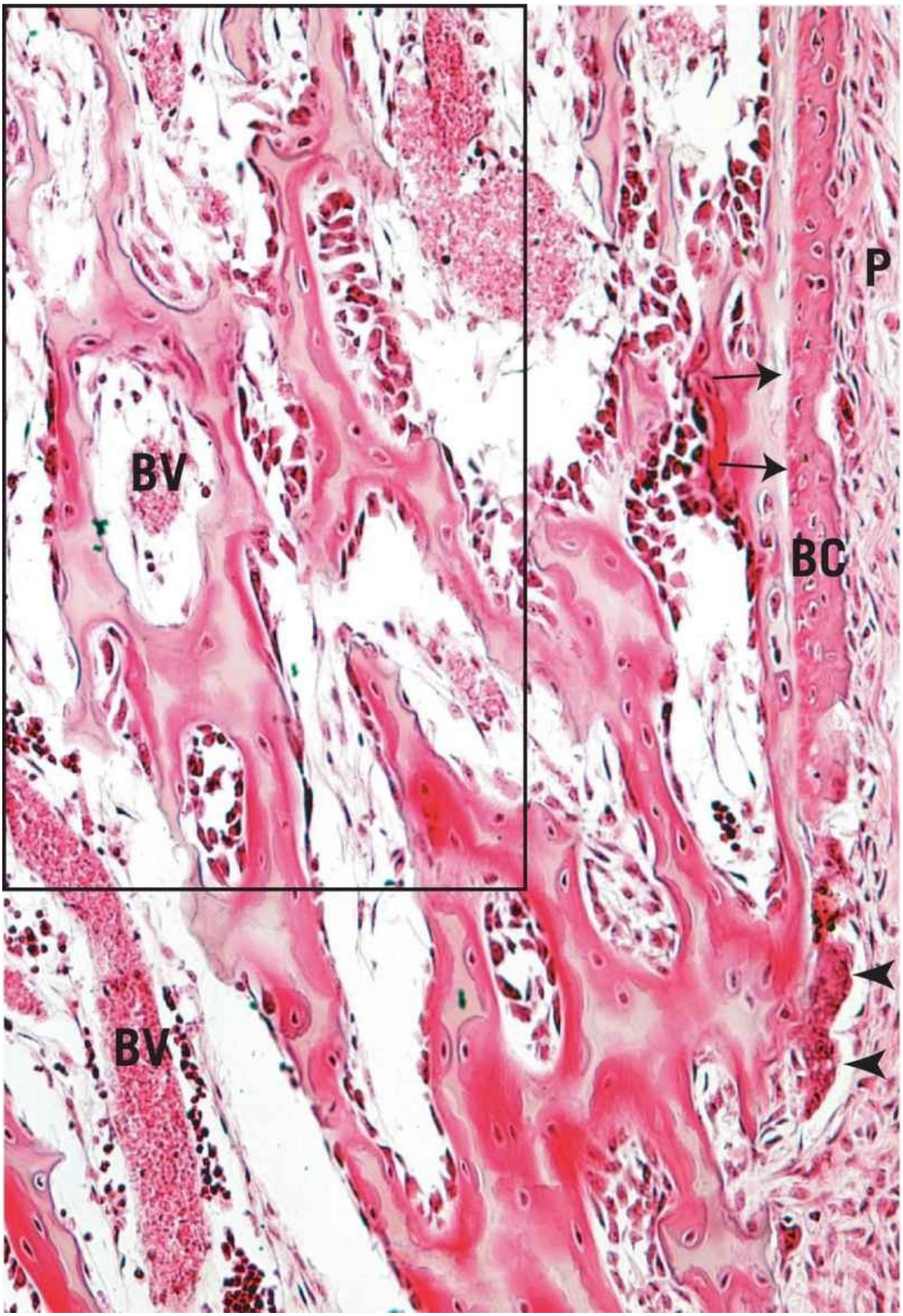
BV
P
BC
BV

FIGURE 1

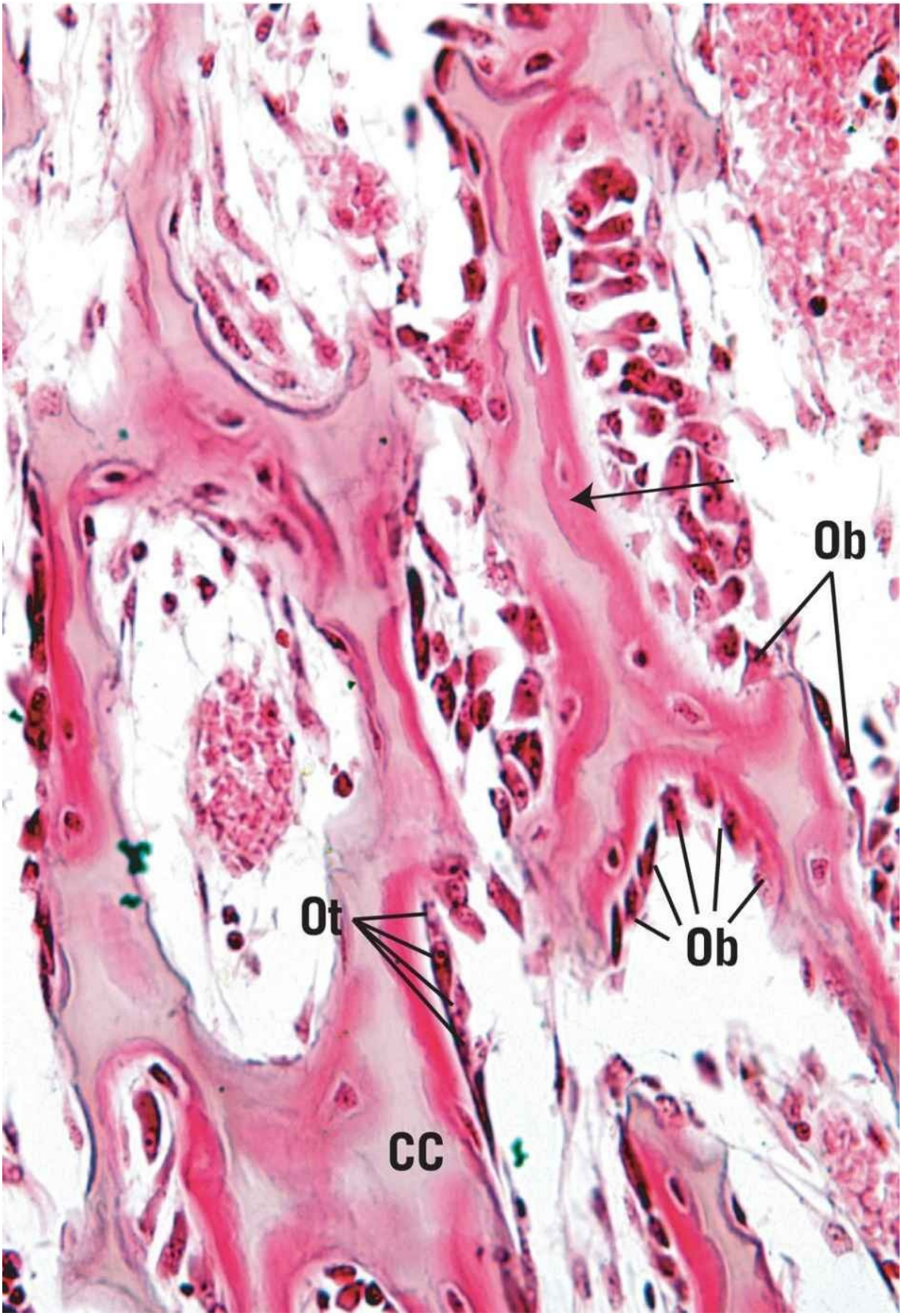
Ob
Ot
Ob
CC

FIGURE 2

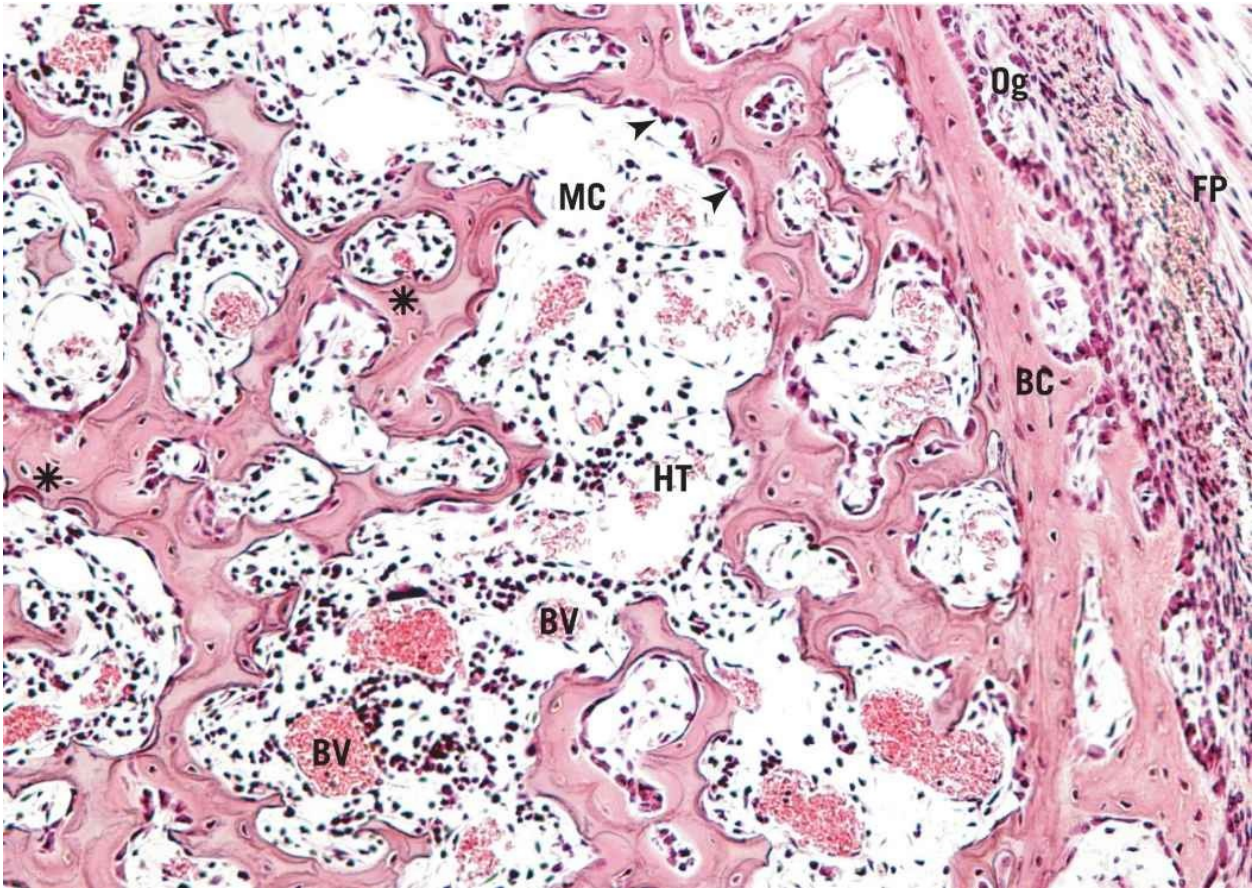

FIGURE 3

PLATE 4-7 Hyaline Cartilage, Electron Microscopy

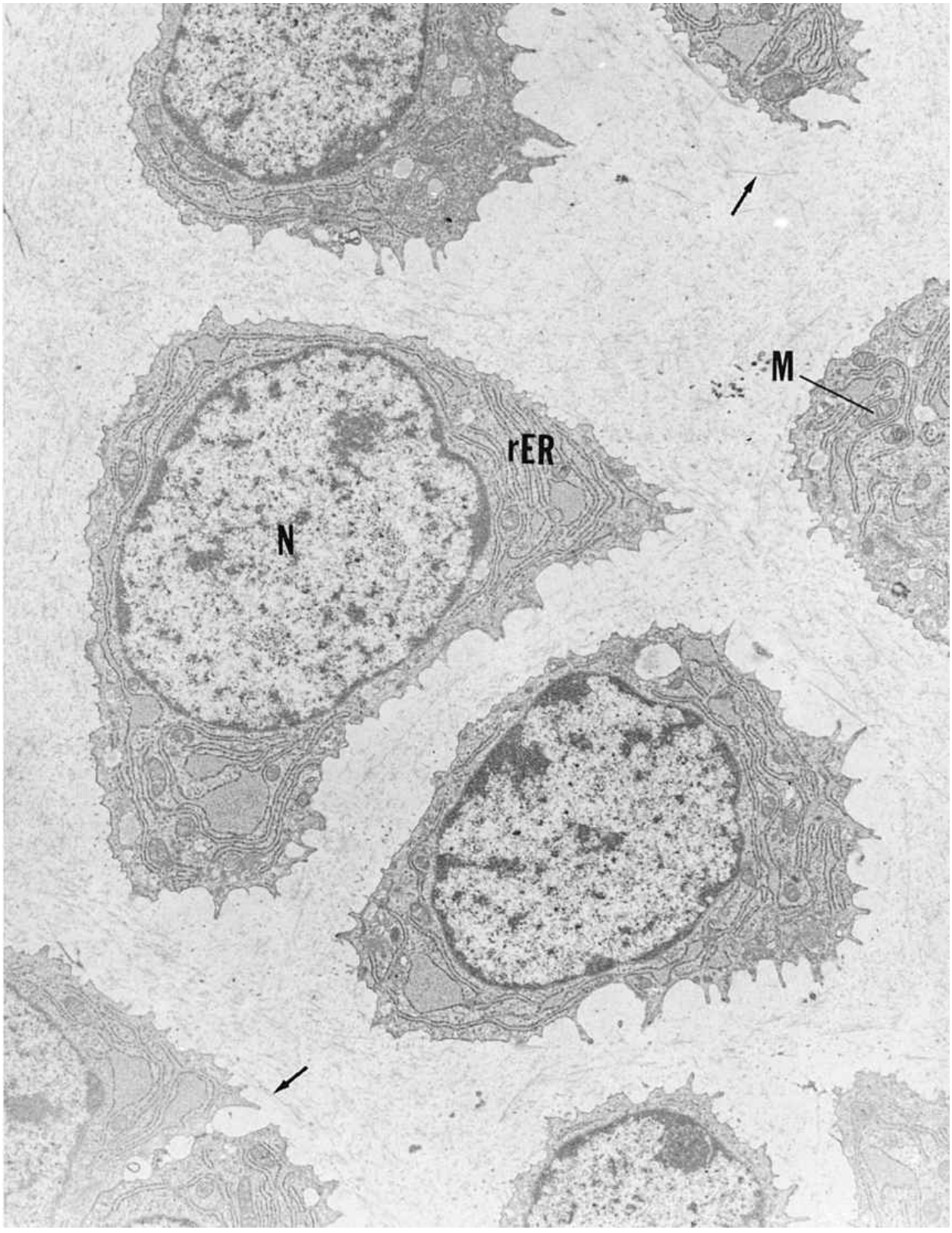

FIGURE 1

FIGURE 1 Hyaline cartilage. Mouse. Electron microscopy. ×6,120.

The hyaline cartilage of a neonatal mouse trachea presents chondrocytes, whose centrally positioned **nuclei** (N) are surrounded with a rich **rough endoplasmic reticulum** (rER) and numerous **mitochondria** (M). The matrix displays fine collagen fibrils (*arrows*). (From Seegmiller R, Ferguson C, Sheldon H. Studies on cartilage, VI: a genetically determined defect in tracheal cartilage. J Ultrastruct Res 1972;38:288–301.)

PLATE 4-8 Osteoblasts, Electron Microscopy

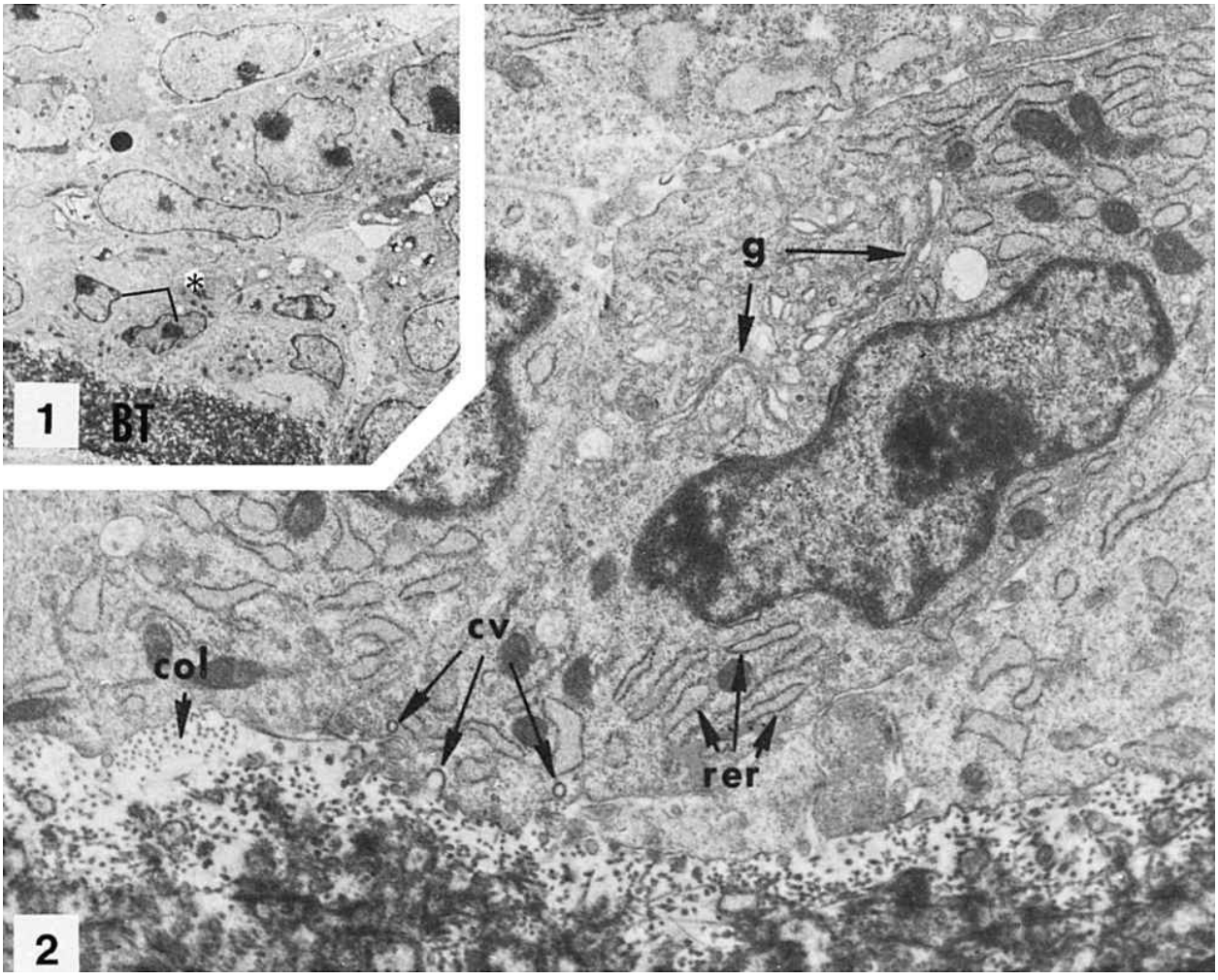

FIGURE 1 AND 2

FIGURE 1 Osteoblasts from long bone. Rat. Electron microscopy. ×1,350.

This low-magnification electron micrograph displays numerous fibroblasts and osteoblasts in the vicinity of a **bony trabecula** (BT). The osteoblasts (*asterisk*) are presented at a higher magnification in Figure 2. (From Ryder M, Jenkins S, Horton J. The adherence to bone by cytoplasmic elements of osteoclast. J Dent Res 1981;60:1349–1355.)

FIGURE 2 Osteoblasts. Rat. Electron microscopy. ×9,450.

Osteoblasts, at higher magnification, present well-developed **Golgi apparatus** (g), extensive **rough endoplasmic reticulum** (rer), and several **coated vacuoles** (cv) at the basal cell membrane. Observe the cross sections of **collagen fibers** (col) in the bone matrix. (From Ryder M, Jenkins S, Horton J. The adherence to bone by cytoplasmic elements of osteoclast. J Dent Res 1981;60:1349–1355.)

PLATE 4-9 Osteoclast, Electron Microscopy

FIGURE 1a Osteoclast from long bone. Rat. Electron microscopy. ×1,800.

Two nuclei of an osteoclast are evident in this section. Observe that the cell is surrounding a bony surface (*asterisk*). The region of the nucleus marked by an *arrowhead* is presented at a higher magnification in Figure 1b.

FIGURE 1b Osteoclast. Rat. Electron microscopy. ×10,800.

This is a higher magnification of a region of Figure 1a. Note the presence of the **nucleus** (N) and its **nucleolus** (n), as well as the **ruffled border** (RB and *arrows*) and **clear zone** (CZ and *arrow*) of the osteoclast. Numerous **vacuoles** (v) of various size may be observed throughout the cytoplasm. (From Ryder M,

Jenkins S, Horton J. The adherence to bone by cytoplasmic elements of osteoclast. J Dent Res 1981;60:1349–1355.)

FIGURE 2 Osteoclasts. Human. Paraffin section. ×600.

The nuclei (N) of these multinuclear cells are located in their **basal region** (BR), away from **Howship's lacunae** (HL). Note that the **ruffled border** (*arrowheads*) is in intimate contact with Howship's lacunae. (Courtesy of Dr. J. Hollinger.)

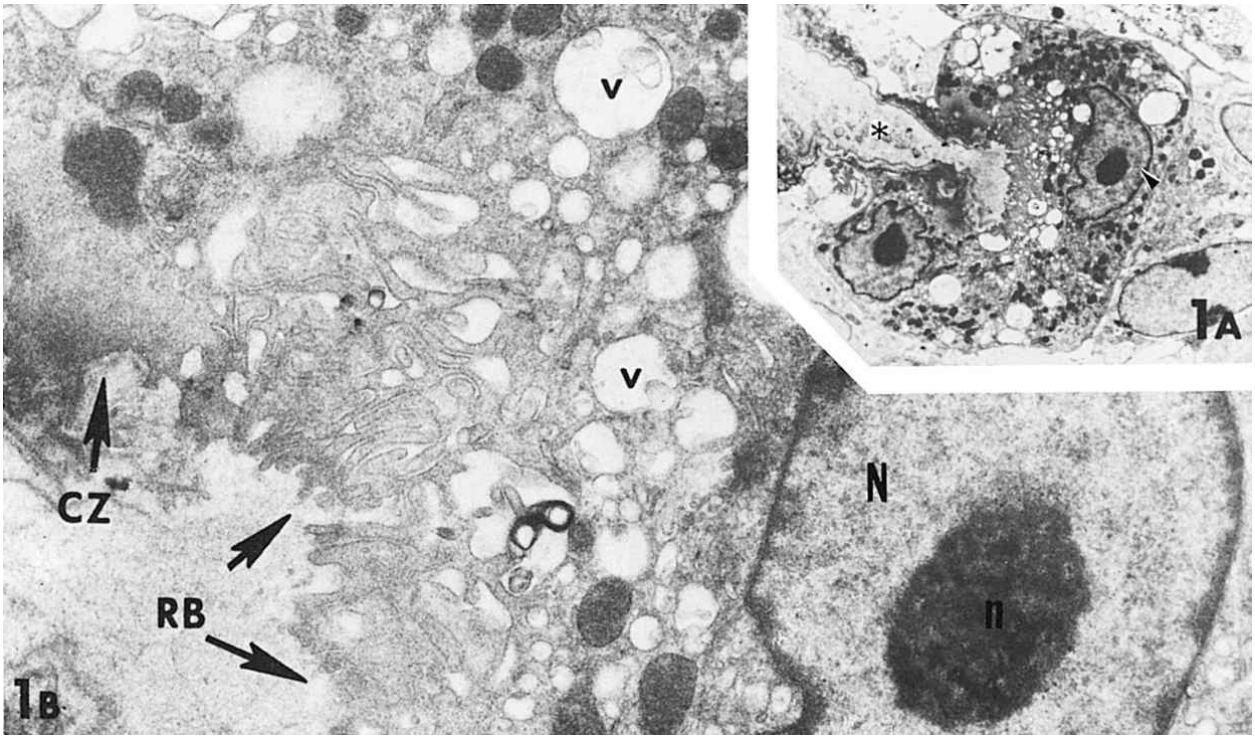

FIGURE 1

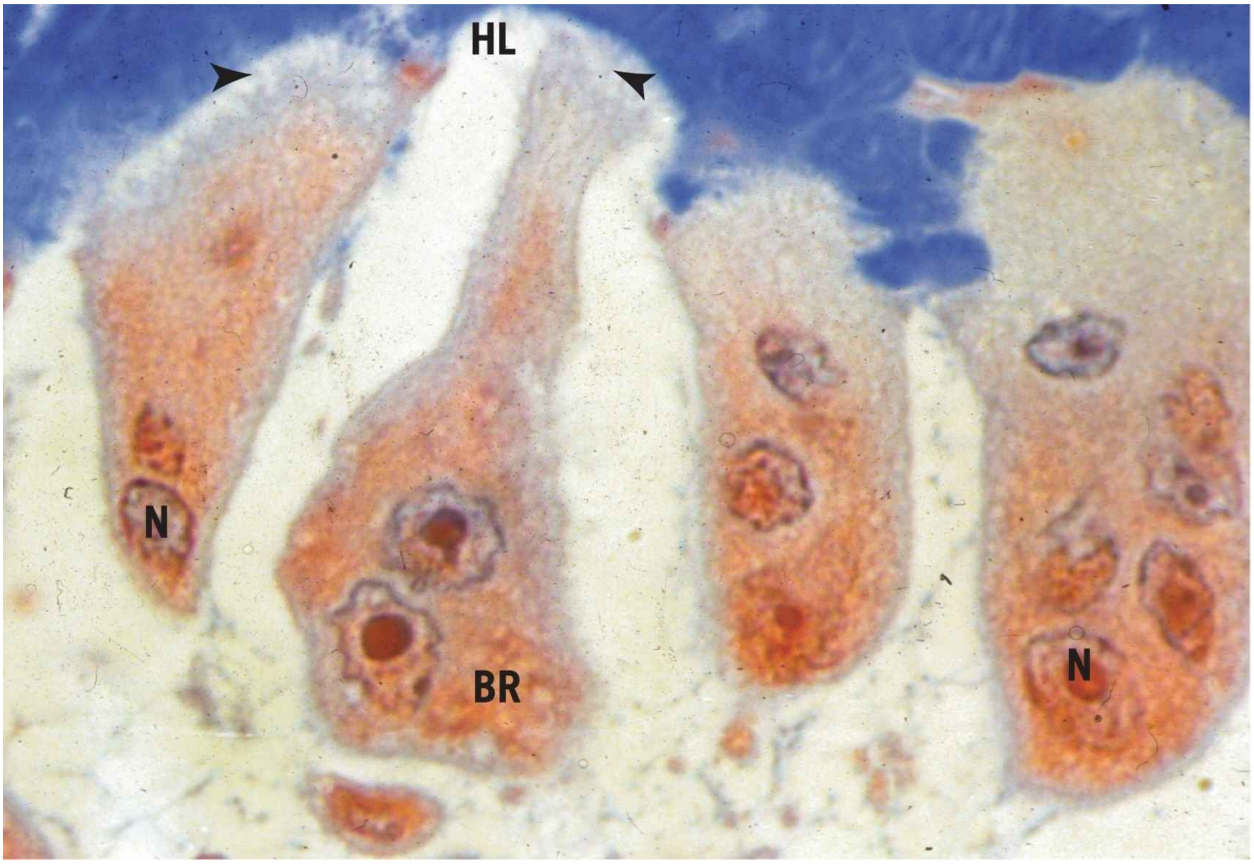

FIGURE 2

Selected Review of Histologic Images

REVIEW PLATE 4-1

FIGURE 1 Decalcified compact bone. Human. l.s. Paraffin section. ×270.

Longitudinal section of decalcified bone displays parallel arrays of **lamellae** (L) and the long **haversian canal** (HC) in the center of the osteon. Nuclei of

osteocytes (Oc) are clearly evident.

FIGURE 2 Undecalcified ground compact bone. x.s. Human. ×270.

This transverse section of undecalcified ground compact bone displays a cross section of two **haversian canals** (HC) connected to each other by a **Volkmann's canal** (VC). Blood vessels that nourish compact bone travel via haversian canals, and it is through Volkmann's canals that they are able to penetrate bone and provide branches to adjacent haversian canals. Observe the **lamellae** (L) whose lacunae are occupied by osteocytes in the living bone.

FIGURE 3 Undecalcified ground compact bone. l.s. Human. ×270.

This longitudinal section of undecalcified ground compact bone displays a **haversian canal** (HC) with parallel arrays of **lamellae** (L) whose lacunae demonstrate canaliculi (*arrows*), tunnel-like spaces through which nutrients and oxygen can be exchanged for the by-products and waste materials of osteocytes.

FIGURE 4 Intramembranous ossification. Pig skull. Paraffin section. ×270.

This is a figure displaying a developing osteon whose **haversian canal** (HC) houses a centrally located **blood vessel** (BV) surrounded by mesenchymal connective tissue. Note that the haversian canal is lined by flat **osteoprogenitor cells** (Op) and the developing osteon contains round, immature **osteocytes** (Oc) in large lacunae. **Osteoblasts** (Ob) cover the developing osteon, which is being formed in mesenchymal connective tissue rich in **blood vessels** (BV) and **mesenchymal cells** (M).

KEY

BV	blood vessel	**M**	mesenchymal cell	**Op**	osteoprogenitor cell
HC	haversian canal	**Ob**	osteoblast	**VC**	Volkmann's canal
L	lamella	**Oc**	osteocyte		

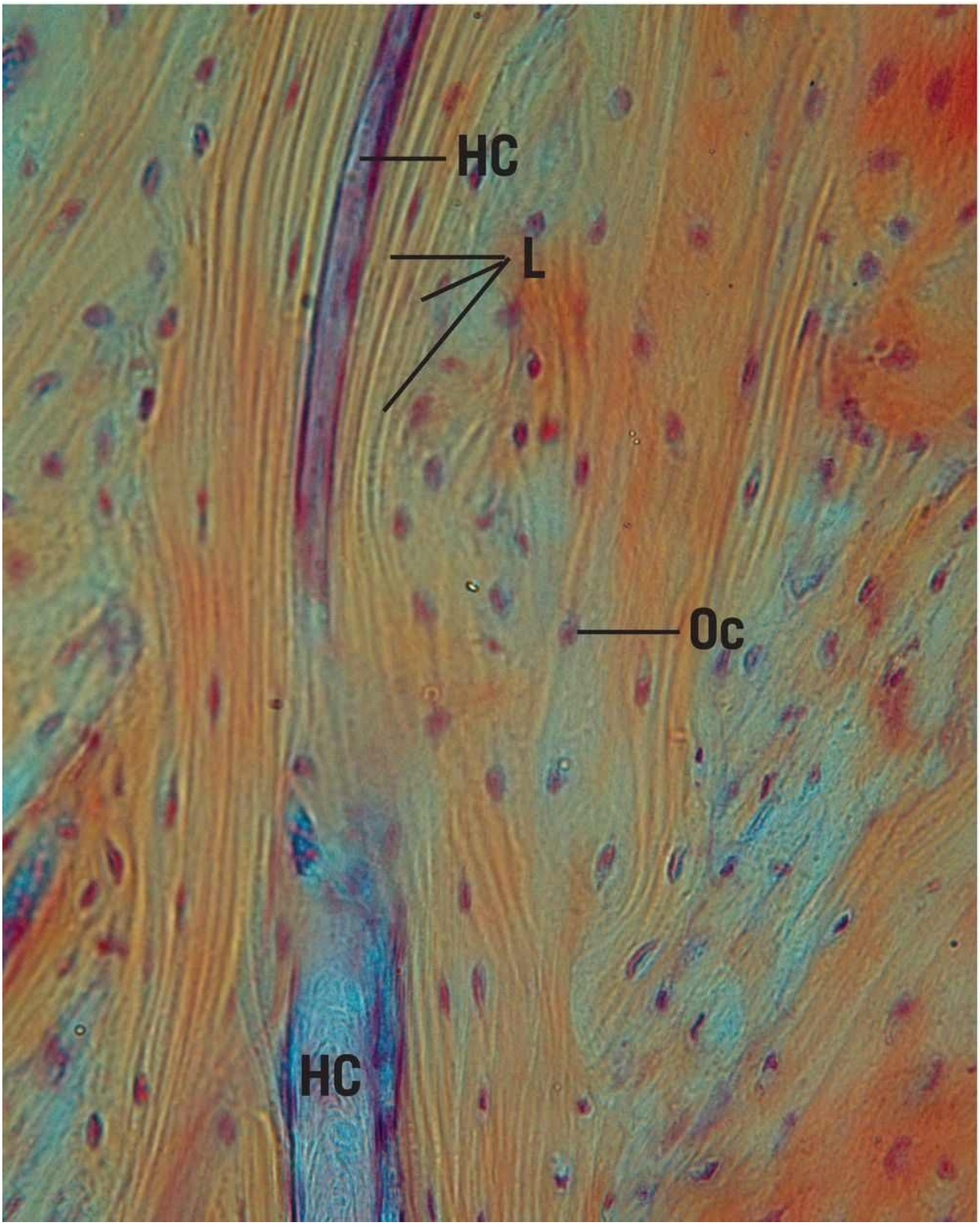

FIGURE 1

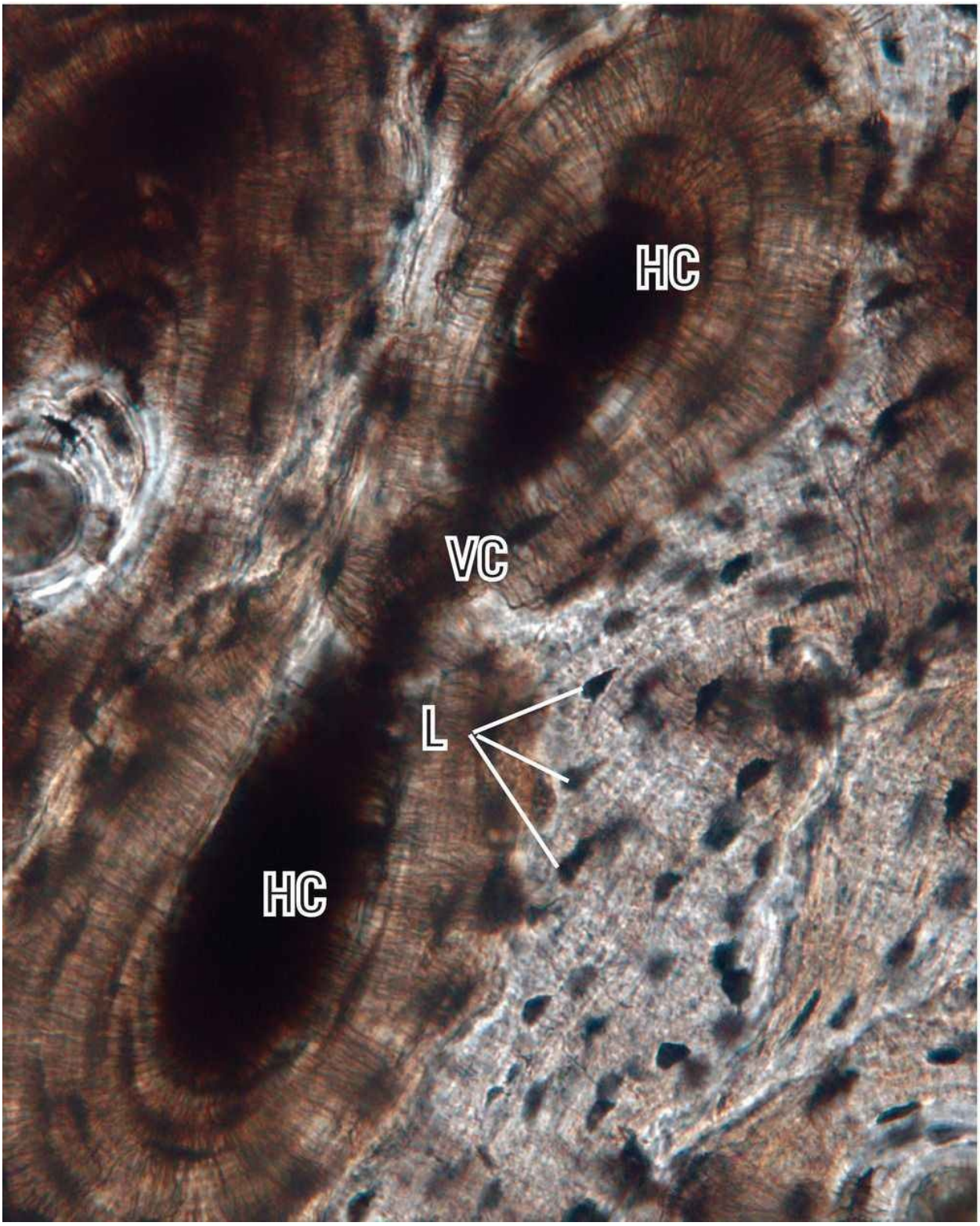

FIGURE 2

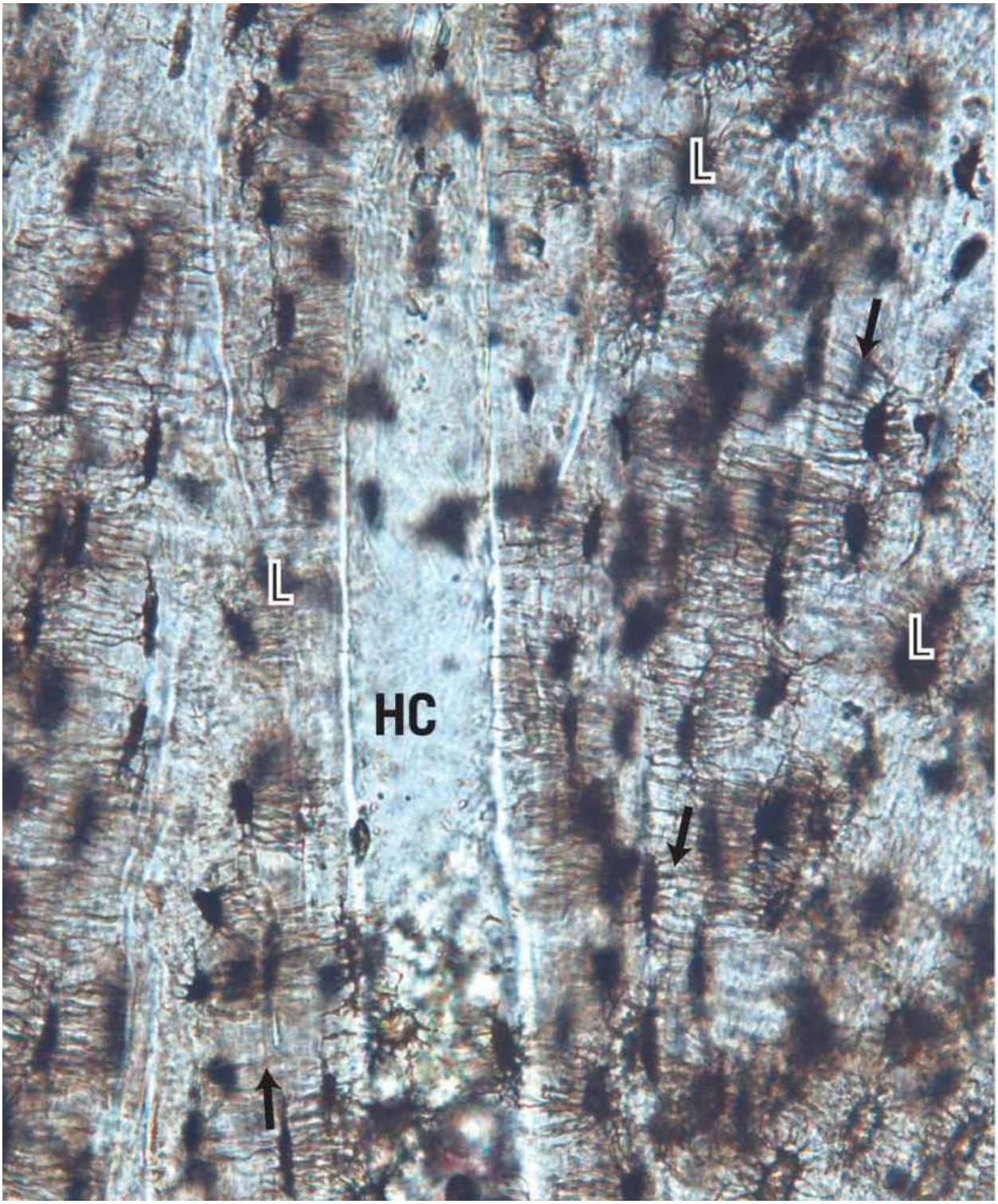

FIGURE 3

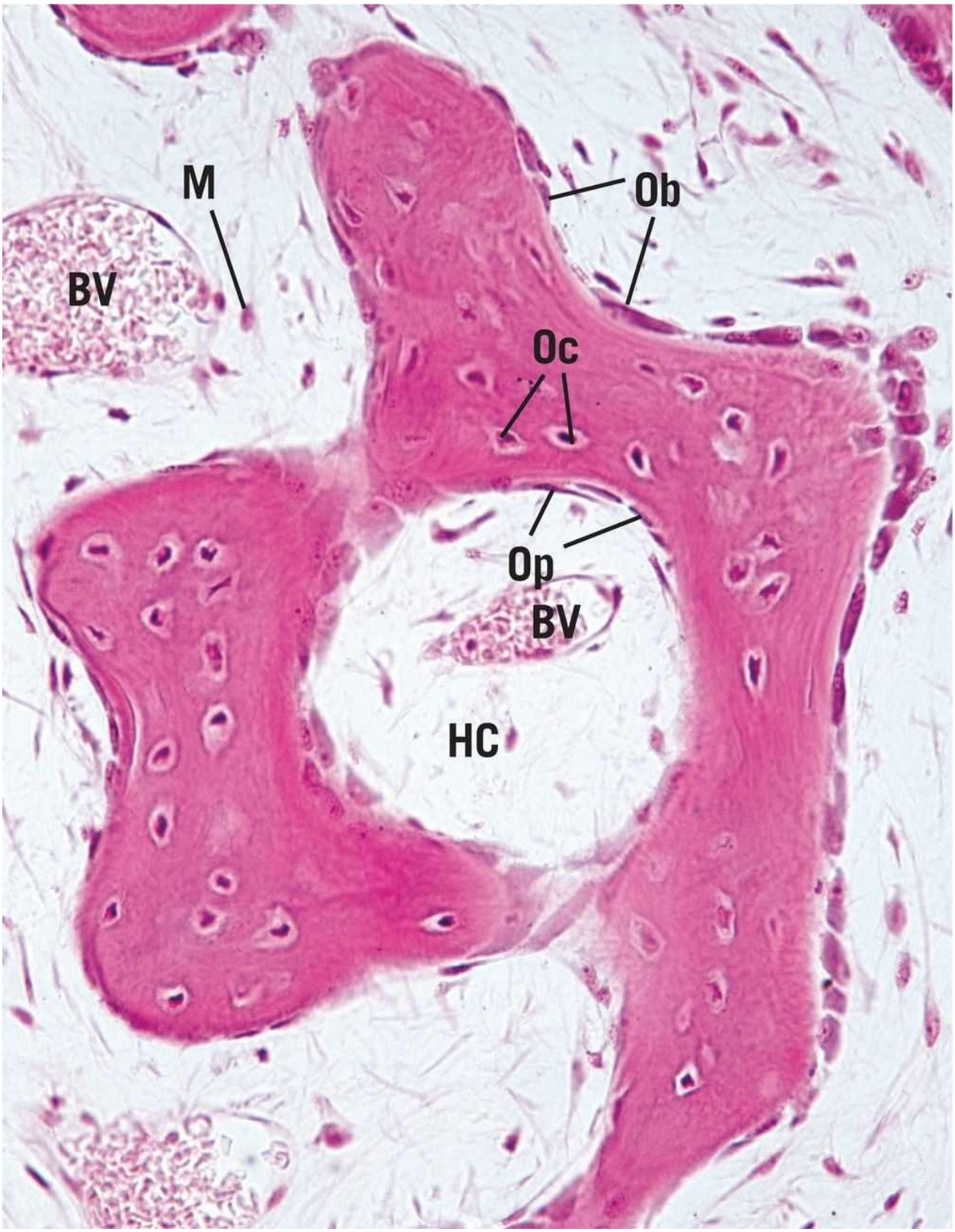

FIGURE 4

REVIEW PLATE 4-2

FIGURE 1 Undecalcified ground compact bone. Rib. Sharpey's fibers. x.s. Human. ×270.

This medium-magnification photomicrograph displays the **tendon** (T) attaching to the rib via **Sharpey's fibers** (*arrows*), continuation of the type I collagen fibers from the tendon into the **outer circumferential lamellae** (OCL) of the compact bone. Note the presence of **osteoblasts** (Ob) covering the surface of the outer circumferential lamellae and the **osteocytes** (Oc) in their lacunae. A **haversian canal** (HC) of the haversian canal system housing a blood vessel is clearly evident.

FIGURE 2 Undecalcified ground compact bone. Rib. Sharpey's fibers. x.s. Human. ×540.

This is a higher magnification of the upper right-hand side of the previous figure. Note that type I collagen fibers of the **tendon** (T) can be followed (*arrowheads*) as it inserts into the **outer circumferential lamellae** (OCL), where they are known as **Sharpey's fibers** (*arrows*). **Osteoblasts** (Ob) and **osteocytes** (Oc) are labeled as well as a **haversian canal** (HC) with its blood vessel and **osteoprogenitor cells** (Op).

KEY

HC	haversian canal	**OCL**	outer circumferential lamellae	**T**	tendon
Ob	osteoblast				
Oc	osteoclast	**Op**	osteoprogenitor cell		

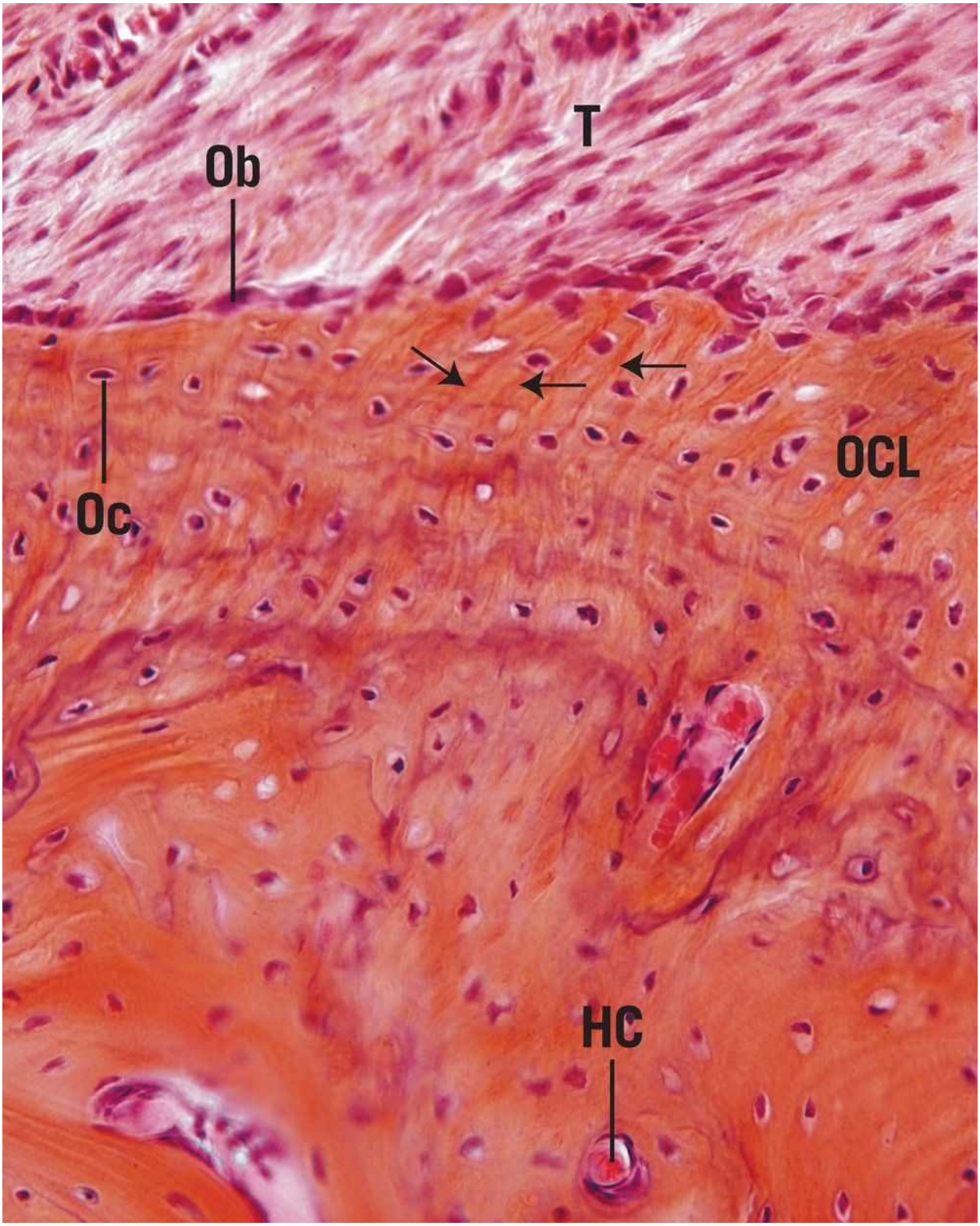

FIGURE 1

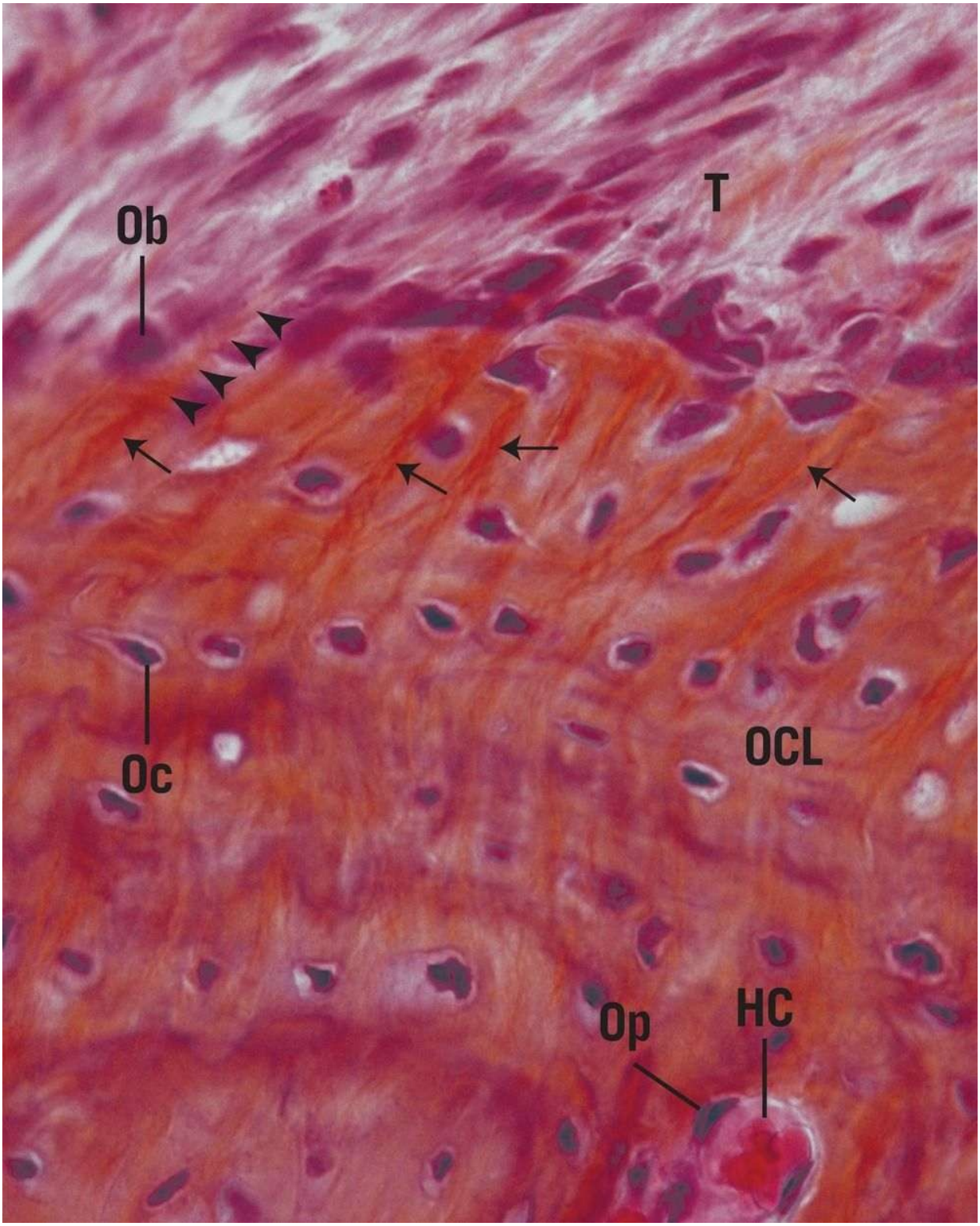

FIGURE 2

Summary of Histologic Organization

I. CARTILAGE

A. Embryonic Cartilage

1. Perichondrium

The **perichondrium** is very thin and cellular.

2. Matrix

The **matrix** is scanty and smooth in appearance.

3. Cells

Numerous, small, round **chondrocytes** are housed in small spaces in the matrix. These spaces are known as **lacunae.**

B. Hyaline Cartilage

1. Perichondrium

The perichondrium has two layers, an outer **fibrous layer**, which contains collagen and fibroblasts, and an inner **chondrogenic layer**, which contains **chondrogenic cells** and **chondroblasts**.

2. Matrix

The **matrix** is smooth and basophilic in appearance. It has two regions, the **territorial (capsular) matrix**, which is darker and surrounds **lacunae**, and the **interterritorial (intercapsular) matrix**, which is lighter in color. The collagen fibrils are masked by the ground substance.

3. Cells

Either **chondrocytes** are found individually in **lacunae**, or there may be two or more chondrocytes (**isogenous group**) in a lacuna. The latter case signifies **interstitial growth**. **Appositional growth** occurs just deep to the perichondrium

and is attributed to **chondroblasts**.

C. Elastic Cartilage

1. Perichondrium

The perichondrium is the same in elastic cartilage as in hyaline cartilage.

2. Matrix

The **matrix** contains numerous dark **elastic fibers** in addition to the **collagen fibrils**.

3. Cells

The cells are **chondrocytes**, **chondroblasts**, and **chondrogenic cells**, as in hyaline cartilage.

D. Fibrocartilage

1. Perichondrium

The perichondrium is usually absent.

2. Matrix

The **ground substance** of matrix is very scanty. Many thick collagen bundles are located between parallel rows of chondrocytes.

3. Cells

The **chondrocytes** in fibrocartilage are smaller than those in hyaline or elastic cartilage, and they are arranged in parallel longitudinal rows between bundles of thick collagen fibers.

II. BONE

A. Decalcified Compact Bone

1. Periosteum

The **periosteum** has two layers, an outer **fibrous layer**, containing **collagen fibers** and **fibroblasts**, and an inner **osteogenic layer**, containing **osteoprogenitor cells** and **osteoblasts**. It is anchored to bone by **Sharpey's**

fibers.

2. Lamellar Systems

Lamellar organization consists of **outer** and **inner circumferential lamellae**, **osteons (haversian canal systems)**, and **interstitial lamellae**.

3. Endosteum

The **endosteum** is a thin membrane that lines the **medullary cavity**, which contains **yellow** or **white bone marrow**.

4. Cells

Osteocytes are housed in small spaces called **lacunae**. **Osteoblasts** and **osteoprogenitor cells** are found in the osteogenic layer of the periosteum, in the endosteum, and in the lining haversian canals. **Osteoclasts** are located in **Howship's lacunae** along resorptive surfaces of bone. **Osteoid**, noncalcified bone matrix, is interposed between the cells of bone and the calcified tissue.

5. Vascular Supply

Blood vessels are found in the periosteum, in the marrow cavity, and in the haversian canals of osteons. Haversian canals are connected to each other by Volkmann's canals.

B. Undecalcified Compact Ground Bone

1. Lamellar Systems

The lamellar organization is clearly evident as wafer-thin layers or **lamellae** constituting bone. They are then organized as **outer** and **inner circumferential lamellae**, **osteons**, and **interstitial lamellae**.

Osteons are cylindrical structures composed of concentric lamellae of bone. Their **lacunae** are empty, but in living bone, they contain osteocytes. **Canaliculi** radiate from **lacunae** toward the central **haversian canal**, which in living bone houses blood vessels, osteoblasts, and osteogenic cells. **Cementing lines** demarcate the peripheral extent of each osteon. **Volkmann's canals** interconnect neighboring haversian canals.

C. Decalcified Cancellous Bone

1. Lamellar Systems

Lamellar organization consists of **spicules** and **trabeculae** of bone.

2. Cells

Cells are as before, in that **osteocytes** are housed in lacunae. **Osteoblasts** line all trabeculae and spicules. Occasionally, multinuclear, large **osteoclasts** occupy **Howship's lacunae**. **Osteoid**, noncalcified bone matrix, is interposed between the cells of bone and the calcified tissue.

Bone marrow occupies the spaces among and between **trabeculae.**

D. Intramembranous Ossification

1. Ossification Centers

Centers of ossification are vascularized areas of **mesenchymal connective tissue** where **mesenchymal cells** probably differentiate into **osteoprogenitor cells**, which differentiate into **osteoblasts**.

2. Lamellar Systems

Lamellar organization begins when **spicules** and **trabeculae** form into primitive osteons surrounding blood vessels. The first bone formed is **primary bone (woven bone)**, whose cells are larger and whose fibrillar arrangement is haphazard compared with **secondary (mature) bone**.

3. Cells

The cellular elements of intramembranous ossification are **osteoprogenitor cells**, **osteoblasts**, **osteocytes**, and **osteoclasts**. Additionally, mesenchymal and hemopoietic cells are also present.

E. Endochondral Ossification

1. Primary Ossification Center

The **perichondrium** of the **diaphysis** of the cartilage template becomes vascularized, followed by **hypertrophy** of the centrally located chondrocytes, confluence of contiguous lacunae, calcification of the cartilage remnants, and subsequent **chondrocytic death**. Concomitant with these events, the **chondrogenic cells** of the perichondrium become **osteoprogenitor cells**, which, in turn, differentiate into **osteoblasts**. The osteoblasts form the **subperiosteal bone collar**, thus converting the overlying **perichondrium** into a **periosteum**. A **periosteal bud** invades the diaphysis, entering the confluent **lacunae** left empty

by the death of chondrocytes. Osteogenic cells give rise to osteoblasts, which elaborate bone on the **trabeculae of calcified cartilage**. Hemopoiesis begins in the primitive medullary cavity; **osteoclasts** (and, according to some, chondroclasts) develop, which resorb the bone-covered trabeculae of calcified cartilage as the subperiosteal bone collar becomes thicker and elongated.

2. Secondary Ossification Center

The **epiphyseal (secondary) center of ossification** is initiated somewhat after birth. It begins in the center of the epiphysis and proceeds radially from that point, leaving cartilage only at the **articular surface** and at the interface between the epiphysis and the diaphysis, the future **epiphyseal plate**.

3. Epiphyseal Plate

The **epiphyseal plate** is responsible for the future lengthening of a long bone. It is divided into five zones: (1) **zone of reserve cartilage**, a region of haphazardly arranged chondrocytes; (2) **zone of cell proliferation**, where chondrocytes are arranged in rows whose longitudinal axis parallels that of the growing bone; (3) **zone of cell maturation and hypertrophy**, where cells enlarge and the matrix between adjoining cells becomes very thin; (4) **zone of calcifying cartilage**, where lacunae become confluent and the matrix between adjacent rows of chondrocytes becomes calcified, causing subsequent chondrocytic death; and (5) **zone of provisional ossification**, where osteoblasts deposit bone on the calcified cartilage remnants between the adjacent rows. Osteoclasts (and, according to some, chondroclasts) resorb the calcified complex.

CHAPTER 5

BLOOD AND HEMOPOIESIS

CHAPTER OUTLINE

TABLES

Table 5-1 Formed Elements of Blood p. 121
Table 5-2 Hemopoietic Growth Factors p. 125

PLATES

Plate 5-1 Circulating Blood p. 128
Figure 1 Red blood cells. Human
Figure 2 Neutrophils. Human
Figure 3 Eosinophils. Human
Figure 4 Basophils. Human
Figure 5 Monocytes. Human
Figure 6 Lymphocytes. Human
Plate 5-2 Circulating Blood (Drawing) p. 130
Plate 5-3 Blood and Hemopoiesis p. 131
Plate 5-4 Bone Marrow and Circulating Blood p. 132
Figure 1 Bone marrow. Human
Figure 2 Bone marrow. Human
Figure 3 Blood smear. Human. Wright's stain
Figure 4 Bone marrow smear. Human. Wright's stain
Plate 5-5 Erythropoiesis p. 134
Figure 1 Human marrow smear. Proerythroblast
Figure 2 Human marrow smear. Basophilic erythroblast
Figure 3 Human marrow smear. Polychromatophilic erythroblast
Figure 4 Human marrow smear. Orthrochromatophilic erythroblast
Figure 5 Human marrow smear. Reticulocyte
Figure 6 Human marrow smear. Erythrocyte
Plate 5-6 Granulocytopoiesis p. 135
Figure 1 Human bone marrow smear. Myoblast
Figure 2 Human bone marrow smear. Promyelocyte
Figure 3a Human bone marrow smear. Eosinophilic myelocyte.
Figure 3b Human bone marrow smear. Neutrophilic myelocyte
Figure 4a Human bone marrow smear. Eosinophilic metamyelocyte.
Figure 4b Human bone marrow smear. Neutrophilic metamyelocyte
Figure 5a Human bone marrow smear. Eosinophilic stab cell.
Figure 5b Human bone marrow smear. Neutrophilic stab cell
Figure 6 Human bone marrow smear. Neutrophil
Review Plate 5-1 p. 136
Figure 1 Blood smear. Human. RBCs, lymphocytes, eosinophils, platelets
Figure 2 Blood smear. Human. RBCs, lymphocytes, neutrophils, platelets
Figure 3 Blood smear. Human. RBCs, monocytes, neutrophils, platelets
Figure 4 Bone marrow smear. Human. Wright's stain
Review Plate 5-2 p. 138
Figure 1 Blood smear. Human. Erythrocytes and platelets. Electron microscopy (EM)
Figure 2 Blood smear. Human. Lymphocytes and erythrocytes. Electron microscopy (EM)
Figure 3 Blood smear. Human. Monocytes and erythrocytes. Electron microscopy (EM)
Figure 4 Blood smear. Human. Eosinophil and erythrocytes. Electron microscopy (EM)

The total volume of blood in an average person is approximately 5 L; it is a **specialized type of connective tissue** composed of cells, cell fragments, and a fluid, called plasma. Blood circulates throughout the body and is well adapted for its manifold functions in transporting nutrients, oxygen, waste products, carbon dioxide, hormones, cells, and other substances. Moreover, blood also functions in the maintenance of body temperature.

Formed Elements of Blood

The formed elements of blood are red blood cells (erythrocytes), white blood cells (leukocytes), and platelets (see Table 5-1).

- **Red blood cells** (**RBC**), the most populous, are anucleated and function entirely within the circulatory system by transporting oxygen and carbon dioxide to and from the tissues of the body.
- **White blood cells** (**WBC**) perform their functions outside the circulatory system and use the bloodstream as a mode of transportation to reach their destinations.
- There are two major categories of white blood cells, **agranulocytes** and **granulocytes**. Lymphocytes and monocytes compose the first group, whereas neutrophils, eosinophils, and basophils compose the latter.
    - **Lymphocytes** are the basic cells of the immune system, and, although there are three categories (**T lymphocytes**, **B lymphocytes**, and **null cells**), special immunocytochemical techniques are necessary for their identification.
    - When **monocytes** leave the bloodstream and enter the connective tissue spaces, they become known as **macrophages**, cells that function in phagocytosis of particulate matter as well as in assisting lymphocytes in their immunologic activities. **Granulocytes** are recognizable by their distinctive specific granules, whose coloration provides the classification for these cells.
    - Granules of **neutrophils** possess very limited affinity to stains, whereas those of **eosinophils** stain a reddish-orange color and those of **basophils** stain a dark blue color with those specific dyes that are used in studying blood and bone marrow smears. Neutrophils function in **phagocytosis** of bacteria, and because of that, they are occasionally referred to as microphages. Eosinophils participate in antiparasitic activities and phagocytose antigen-antibody complexes. Although the precise function

of basophils is unknown, the contents of their granules are similar to those of mast cells and they also release these pharmacologic agents via degranulation. Additionally, basophils also produce and release other pharmacologic agents from the arachidonic acid in their membranes.

- Circulating blood also contains cell fragments known as **platelets** (**thrombocytes**). These small, oval-to-round structures, derived from **megakaryocytes** of the bone marrow, function in hemostasis, the clotting mechanism of blood.

Table 5-1 Formed Elements of Blood

Element	Diameter (μm)		No./mm³	% of Leukocytes	Granules	Function	Nucleus
	Smear	Section					
Erythrocyte	7–8	6–7	5 × 106 (males) 4.5 × 106 (females)		None	Transport of O_2 and CO_2	None
Lymphocyte	8–10	7–8	1,500–2,500	20–25	Azurophilic only	Immunologic response	Large round acentric
Monocyte	12–15	10–12	200–800	3–8	Azurophilic only	Phagocytosis	Large, kidney-shaped
Neutrophil	9–12	8–9	3,500–7,000	60–70	Azurophilic and small specific (neutrophilic)	Phagocytosis	Polymorphous
Eosinophil	10–14	9–11	150–400	2–4	Azurophilic and large specific (eosinophilic)	Phagocytosis of antigen-antibody complexes and control of parasitic diseases	Bilobed (sausage-shaped)
Basophil	8–10	7–8	50–100	0.5–1	Azurophilic and large specific (basophilic) granules (heparin and histamine)	Perhaps assists in initiating the inflammatory response	Large, S-shaped
Platelets	2–4	1–3	250,000–400,000		Granulomere	Agglutination and clotting	None

Plasma

Plasma, the fluid component of blood, constitutes approximately 55% of the total blood volume.

- It is composed mostly of water (90%), which contains electrolytes and ions (1%), such as calcium, sodium, potassium, and bicarbonate; larger molecules (9%), namely, **albumins**, **globulins**, and **complement proteins** and **clotting proteins**, including **fibrinogen**; and other organic compounds as varied as amino acids, lipids and lipoproteins, vitamins, hormones, and cofactors.
- Subsequent to clotting, a straw-colored **serum** is expressed from blood. This fluid is identical to plasma but contains no fibrinogen or other components necessary for the clotting reaction.

Hemopoiesis

Circulating blood cells have relatively short life spans and must be replaced

continuously by newly formed cells. This process of blood cell replacement is known as **hemopoiesis** (hematopoiesis).

- All blood cells develop from a single pluripotential precursor cell known as the **pluripotential hemopoietic stem cell** (**PHSC**).
- These cells undergo mitotic activity, whereby they give rise to two types of **multipotential hemopoietic stem cells**, **CFU-GEMM** (colony-forming unit-granulocyte, erythrocyte, monocyte, megakaryocyte; previously known as CFU-S) and **CFU-Ly** (colony-forming unit-lymphocyte).
- Most PHSCs and other hemopoietic stem cells of adults are located in the **red bone marrow** of short and flat bones. Both CFU-GEMM and CFU-Ly will give rise to a progression of **progenitor cells** that are unipotential, that is, they are committed to the formation of a single cell line (with the exception of CFU-GM that is bipotential). Progenitor cells resemble lymphocytes and are not recognized by their morphology but only by the chemical signals that they possess on their cell surface. Progenitor cells differentiate to form **precursor cells** that are incapable of self renewal (i.e., while they can undergo mitosis, they can produce only cells that are more differentiated) but are recognizable histologically and are named according to their stage in the formation of their particular cell line.

The marrow of long bones is red in young individuals, but when it becomes infiltrated by fat in the adult, it takes on a yellow appearance and is known as yellow marrow.

- Although it was once believed that adipose cells accumulated the fat, it is now known that the cells actually responsible for storing fat in the marrow are the **adventitial reticular cells**.
- Stem cells, in response to various hemopoietic growth factors, undergo cell division and maintain the population of circulating erythrocytes, leukocytes, and platelets.
- As indicated above, the nomenclature developed for the cells described below is based on their colorations with Wright or Giemsa's modification of the Romanowsky-type stains as applied to blood and bone marrow smears used in hematology.

Erythrocytic Series

- Erythrocyte development proceeds from **CFU-GEMM**, which, in response

to elevated levels of **erythropoietin**, gives rise to the progenitor cell, known as BFU-E (burst-forming units-erythrocyte), which, in response to lower erythropoietin levels, then give rise to another progenitor cell, CFU-E (colony-forming units-erythrocyte).

- Although there are several generations of **CFU-E**, the later ones form erythrocyte precursors that are recognizable histologically as **proerythroblasts**.
  - These cells give rise to **basophilic erythroblasts**, which, in turn, undergo cell division to form **polychromatophilic erythroblasts**, which will divide mitotically to form **orthochromatophilic erythroblasts** (**normoblasts**).
  - Cells of this stage no longer divide, will extrude their nuclei, and differentiate into **reticulocytes** (not to be confused with reticular cells of connective tissue), which, in turn, become mature red blood cells. Reticulocytes are stained with methylene blue for manual or thiazole orange for automated counting.

Granulocytic Series

The development of the granulocytic series is initiated from the multipotential **CFU-GEMM**.

- The first histologically distinguishable member of this series is the precursor cell **myeloblast**, which gives rise mitotically to **promyelocytes**, which also undergo cell division to yield **myelocytes**.
- Myelocytes are the first cells of this series to possess specific granules; therefore, neutrophilic, eosinophilic, and basophilic myelocytes may be recognized.
- The next cells in the series are **metamyelocytes**, which no longer divide but differentiate into **band** (**stab**) cells, the juvenile form, which will become mature granulocytes that enter the bloodstream.

Histophysiology

I. COAGULATION

Coagulation is the result of the exquisitely controlled interaction of a number of plasma proteins and coagulation factors. The regulatory mechanisms are in place so that coagulation typically occurs only if the endothelial lining of the vessel becomes injured.

- In the intact blood vessel, the endothelium manufactures inhibitors of platelet aggregation (NO and prostacyclins) as well as display agents, such as thrombomodulin and heparin-like molecule, on their luminal plasmalemmae that block coagulation.
- However, if the *wall of the blood vessel and the endothelium* or the *endothelium only* is damaged, the endothelial cells switch from producing and displaying antiaggregation and anticoagulation agents and release **tissue factor** (tissue thromboplastin is released also by the connective tissue cells that are exposed to blood), **von Willebrand's factor**, and **endothelins**.
- Tissue factor complexes with **factor VIIa** to catalyze the conversion of factor X to its active form, the protease **factor Xa**,
- von Willebrand's factor activates platelets, facilitating the adhesion of platelets to the exposed laminin and collagens, and induces them to release ADP and thrombospondin, which encourages their adhesion to each other; and endothelin stimulates the contraction of vascular smooth muscle cells in the region to constrict the damaged blood vessel and thus minimize blood loss.
- The process of coagulation ensues in one of two convergent pathways, **extrinsic** and **intrinsic**, both of which lead to the final step of converting fibrinogen to fibrin.
    - The extrinsic pathway has a faster onset and depends on the release of tissue factor in response to damage to both the wall and the endothelium of the blood vessel.
    - The intrinsic pathway is a response to damage to the endothelium only. It is initiated slower, is dependent on contact between vessel wall collagen and platelets (or factor XII), and requires the presence of von Willebrand's factor and **factor VIII**.
    - The last two factors form a complex that not only binds to exposed collagen but also attaches to receptor sites on the platelet plasmalemma, affecting platelet aggregation and adherence to the vessel wall.

- The two pathways intersect at the conversion of factor X to factor Xa and from that point on the remaining steps of the coagulation pathway are referred to as the **common pathway**.

II. NEUTROPHIL FUNCTION

Neutrophils possess three types of granules: specific granules, azurophilic granules, and tertiary granules.

- **Specific granules** (0.1 μm in diameter) contain pharmacologic agents and enzymes that permit the neutrophils to perform their antimicrobial roles.
- **Azurophilic granules** (0.5 μm in diameter) are lysosomes, containing the various lysosomal hydrolases, as well as myeloperoxidase, bacterial permeability increasing protein, lysozyme, and collagenase.
- **Tertiary granules** contain glycoproteins that are dedicated for insertion into the cell membrane; they also house gelatinase and cathepsins.

Neutrophils use the contents of the three types of granules to perform their antimicrobial function. When neutrophils arrive at their site of action, they exocytose the contents of their granules. Gelatinase increases the neutrophil's capability of migrating through the basal lamina, and the glycoproteins of the tertiary granules aid in the recognition and phagocytosis of bacteria into phagosomes of the neutrophil. Azurophilic granules and specific granules fuse with and release their hydrolytic enzymes into the phagosomes, thus initiating the enzymatic degradation of the microorganisms.

- In addition to the enzymatic degradation, microorganisms are also destroyed by the capability of neutrophils to undergo a sudden increase in O_2 utilization known as a **respiratory burst**, whereby O_2 is converted by the enzyme NADPH oxidase into **superoxides** (O_2^-).
- The superoxide is converted into **hydrogen peroxide** by superoxide dismutase, and the enzyme myeloperoxidase combines chloride ions and hydrogen peroxide into **hypochlorous acid**.
- All three of these highly reactive compounds destroy bacteria within the phagosomes. Frequently, the avid response of neutrophils results in the release of some of these highly potent compounds into the surrounding connective tissue, precipitating tissue damage. The neutrophils also produce **leukotrienes** from plasmalemma arachidonic acids to aid in the initiation of

an inflammatory response. Subsequent to the performance of these functions, the neutrophils die and become a major component of **pus**.

III. POSTNATAL HEMOPOIESIS

Hemopoiesis in the adult involves a single type of stem cell, the **pluripotential hemopoietic stem cell** (**PHSC**), which resembles a lymphocyte and is a member of the **null cell** population of lymphocytes. PHSCs are located in large numbers in the bone marrow, but they are also present in circulating blood. These cells have a high mitotic index and form more PHSCs as well as two **multipotential hemopoietic stem cells**, **CFU-GEMM** and **CFU-Ly**. Morphologically, CFU-GEMM and CFU-Ly are identical to PHSCs, but they have a more limited potential.

- CFU-GEMM is also referred to as the **myeloid stem cell**, since it will give rise to **BFU-E** (and/or **CFU-E**), the progenitor of erythrocytes; **CFU-Eo**, the progenitor of eosinophils; **CFU-Ba**, the progenitor of basophils; and **CFU-GM**, which will give rise to **CFU-G** and **CFU-M**, the progenitors of neutrophils and monocytes, respectively.
- CFU-Ly, known as the **lymphoid stem cell**, will give rise to CFU-LyB and CFU-LyT, the progenitors of B and T lymphocytes, respectively.

Stem cells and **progenitor cells** resemble lymphocytes, whereas **precursor cells** can be recognized histologically as members of a cell population that will differentiate into a particular blood cell. Furthermore, stem cells are less committed than are progenitor cells.

Several **hemopoietic growth factors** activate and promote hemopoiesis. These act by binding to plasma membrane receptors of their target cell, controlling their mitotic rate as well as the number of mitotic events. Additionally, they stimulate cell differentiation and enhance the survival of the progenitor cell population (Table 5-2). The best known factors are

- **erythropoietin** (acts on BFU-E and CFU-E),
- **interleukins (IL-1, IL-3, IL-6** act on PHSC, CFU-GEMM, and CFU-Ly),
- **interleukin-7** (acts on CFU-Ly-B and CFU-Ly-T),
- **granulocyte-macrophage colony–stimulating factor** (acts on granulocyte and monocyte progenitor cells),
- **granulocyte colony–stimulating factor** (acts on granulocyte progenitor cells),

- **macrophage colony–stimulating factor** (acts on monocyte progenitor cells), and
- stem cell factor (stimulates proliferation of pluripotential and multipotential stem cells and the formation of mast cells).

Table 5-2 Hemopoietic Growth Factors

Factors	Principal Action	Site of Origin
Stem cell factor (steel factor, c-kit ligand)	Stimulate proliferation of pluripotential and multipotential stem cells and the formation of mast cells	Stromal cells of bone marrow
GM-CSF	Promotes CFU-GM mitosis and differentiation; facilitates granulocyte activity	T cells; endothelial cells
G-CSF	Promotes CFU-G mitosis and differentiation; facilitates neutrophil activity	Macrophages; endothelial cells
M-CSF	Promotes CFU-M mitosis and differentiation	Macrophages; endothelial cells
IL-1	In conjunction with IL-3 and IL-6, it promotes proliferation of PHSC, CFU-GEMM, and CFU-Ly; suppresses erythroid precursors	Monocytes; macrophages and endothelial cells
IL-2	Stimulates activated T- and B-cell mitosis; induces differentiation of NK cells	Activated T cells
IL-3	In conjunction with IL-1 and IL-6, it promotes proliferation of PHSC, CFU-GEMM, and CFU-Ly as well as all unipotential precursors (except for LyB and LyT); also promotes formation of BFU-E	Activated T and B cells
IL-4	Stimulates T- and B-cell activation and development of mast cells and basophils; also promotes formation of BFU-E	Activated T cells
IL-5	Promotes CFU-Eo mitosis and activates eosinophils	T cells
IL-6	In conjunction with IL-1 and IL-3, it promotes proliferation of PHSC, CFU-GEMM, and CFU-Ly; also facilitates CTL and B-cell differentiation	Monocytes and fibroblasts
IL-7	Promotes differentiation of CFU-LyB and CFU-LyT, and enhances differentiation of NK cells	Stromal cells
IL-8	Induces neutrophil migration and degranulation	Leukocytes, endothelial cells, and smooth muscle cells
IL-9	Induces mast cell activation and proliferation; modulates IgE production; promotes T helper cell proliferation	T helper cells
IL-10	Inhibits cytokine production by macrophages, T cells, and NK cells; facilitates CTL differentiation and proliferation of B cells and mast cells	Macrophages and T cells
IL-12	Stimulates NK cells; enhances TCL and NK cell function	Macrophages
IL-15	NK cell maturation	Macrophages
γ-Interferons	Activate B cells and monocytes; enhance CTL differentiation; augment the expression of class II HLA	T cells and NK cells
Erythropoietin	CFU-E differentiation; BFU-E mitosis	Endothelial cells of the peritubular capillary network of kidney; hepatocytes
Thrombopoietin	Proliferation and differentiation of CFU-meg and megakaryoblasts	Hepatocytes and liver sinusoidal lining cells; kidney proximal tubule cells and stromal cells of bone marrow
GATA3 transcription factor	Differentiation of B and T lymphocytes	Expressed in the relevant cells
Ikaros family of transmission factors	Differentiation of B and T lymphocytes	Expressed in the relevant cells
Pax5 transcription factor	B lymphocyte maturation	Expressed in the relevant cells
PU.1 transcription factor	Development of granulocytes, macrophages, and B lymphocytes	Expressed in the relevant cells

BFU-E, burst-forming unit-erythrocyte; CFU-E, colony-forming unit-erythrocyte; CTL, cytotoxic T cell; CFU, colony-forming unit (Eo, eosinophil; G, granulocyte; GEMM, granulocyte, erythrocyte, monocyte, megakaryocyte; GM, granulocyte-monocyte; Ly, lymphocyte); CSF, colony-stimulating factor (G,

granulocyte; GM, granulocyte-monocyte; M, monocyte); IL, interleukin; NK, natural killer; PHSC, pluripotential hemopoietic stem cell.
Reprinted from Gartner LP. Textbook of Histology, 4th ed. Philadelphia, PA: Elsevier, 2016, with permission.

IV. LYMPHOCYTES

The three types of lymphocytes—T lymphocytes (T cells), B lymphocytes (B cells), and null cells—are morphologically indistinguishable. It is customary to speak of

- **T cells** as being responsible for the **cellularly mediated immune response** and
- **B cells** as functioning in the **humorally mediated immune response**.
- **Null cells** are few in number, possess no determinants on their cell membrane, and are of two types,
  - **pluripotential hemopoietic stem cells** and
  - **natural killer cells**.

A. T Cells

- **T cells** not only function in the cellularly mediated immune response but also are responsible for the formation of cytokines that, in most instances, facilitate the initiation of the humorally mediated immune response.
- T cells are formed in the bone marrow and migrate to the **thymic cortex** to become immunocompetent cells. They recognize **epitopes** (antigenic determinants) that are displayed by cells possessing **MHC molecules** (**major histocompatibility complex molecules**, also known as human leukocyte antigen, **HLA**).
- There are various subtypes of T cells, each possessing a **T-cell receptor** (**TCR**) surface determinant and **cluster of differentiation determinants** (**CD molecules**). The former recognizes the epitope, whereas the latter recognizes the type of MHC molecule on the displaying cell surface.

The various subtypes of T cells are described in Chapter 9, Lymphoid Tissue.

B. B Cells

B cells bear MHC type II (also known as HLA II) surface markers and **surface**

immunoglobulins (**sIg**) on their plasmalemma. They are formed in and become immunocompetent in the bone marrow. They are responsible for the humoral response, and, under the direction of T_H2 cells and in response to an antigenic challenge, will differentiate into antibody-manufacturing **plasma cells** and **B memory cells**.

C. Natural Killer (NK) Cells

NK cells belong to the null cell population. They possess F_C receptors but no cell surface determinants and are responsible for **nonspecific cytotoxicity** against virus-infected and tumor cells. They also function in **antibody-dependent cell-mediated cytotoxicity** (**ADCC**).

CLINICAL CONSIDERATIONS

NADPH Oxidase Deficiency

Certain individuals suffer from persistent bacterial infection due to a hereditary NADPH oxidase deficiency. The neutrophils of these individuals are unable to effect a respiratory burst and, therefore, are incapable of forming the highly reactive compounds, such as hypochlorous acid, hydrogen peroxide, and superoxide that assist in the killing of bacteria within their phagosomes.

Multiple Myeloma

Multiple myeloma is a relatively uncommon malignant neoplasm with greater incidence in males than females. Its origin is the bone marrow and is characterized by the presence of large numbers of malignant plasma cells that may also be abnormal in morphology. These cells accumulate in the bone marrow of various regions of the skeletal system. Frequently, the cell proliferation is so great in the marrow that the huge number of cells places pressure on the walls of the marrow cavity causing bone pains and even fractures of bones such as the ribs. These cells also produce abnormal proteins such as Bence Jones proteins that enter the urine where they can be detected to provide a diagnosis for multiple myeloma.

Infectious Mononucleosis

Infection with the Epstein-Barr virus causes infectious mononucleosis, also referred to as the “kissing disease,” because it is common among high school

and college-aged individuals and is frequently spread by saliva. Patients suffering from infectious mononucleosis exhibit sore throat, swollen and painful lymph nodes, low energy, and an elevated lymphocyte count. The disease can be life-threatening in immunosuppressed individuals.

Polycythemia Vera

Polycythemia vera (**primary polycythemia**) is a rare disorder of the blood that manifests itself by an excess production of red blood cells and, frequently, platelets, resulting in greater blood volume and an increase in the viscosity of blood. It mainly involves individuals who are in their early 60s, although occasionally it occurs in patients who are in their early 20s. Symptoms may be absent for a number of years after the onset of the condition, but patients suffering from this disorder may exhibit headaches, vertigo, fatigue, shortness of breath, enlarged liver and spleen, burning sensation in the extremities, visual disorders, as well as gingival bleeding and generalized itching. If left untreated, the patient may die within 2 years, but with proper treatment, the life span can be extended by 10 to 20 years.

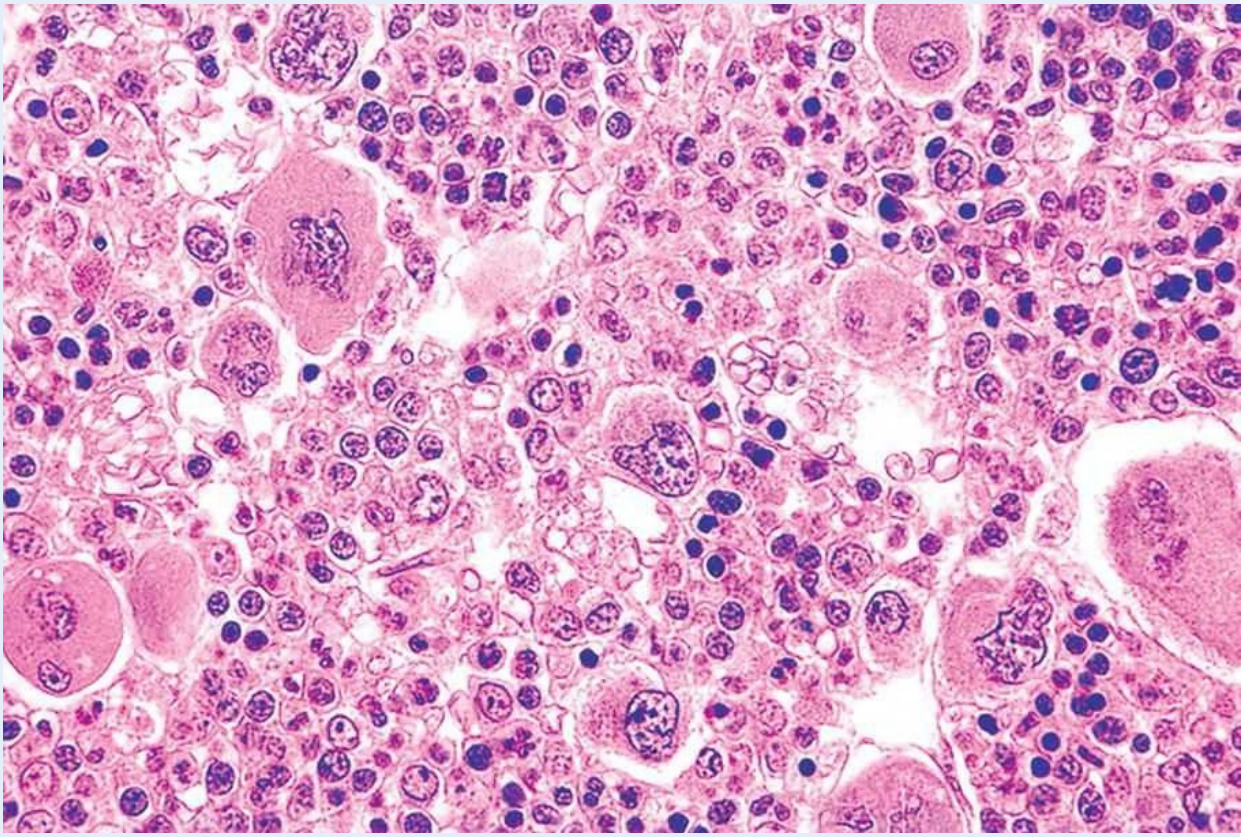

This is a bone marrow biopsy from a middle-aged woman suffering from

polycythemia vera. Observe that the marrow is hypercellular exhibiting an abnormally high numbers of erythrocyte precursors and megakaryocytes. (Reprinted from Mills SE, et al., eds. Sternberg's Diagnostic Surgical Pathology, 6th ed. 2015. p. 698, with permission.)

B-Cell Prolymphocytic Leukemia

B-cell prolymphocytic leukemia is a relatively rare form of leukemia that arises relatively late in life, around 60 years of age, and affects males more frequently than females. The histopathologic picture presents bone marrow smears and blood smears with medium to large prolymphocytes. Usually, the disease is accompanied by an enlargement of the spleen. The prognosis is not good because this type of leukemia is quite aggressive and treatment modalities are not very effective; in fact, they are mostly palliative, and usually the patient succumbs in 2 or 3 years.

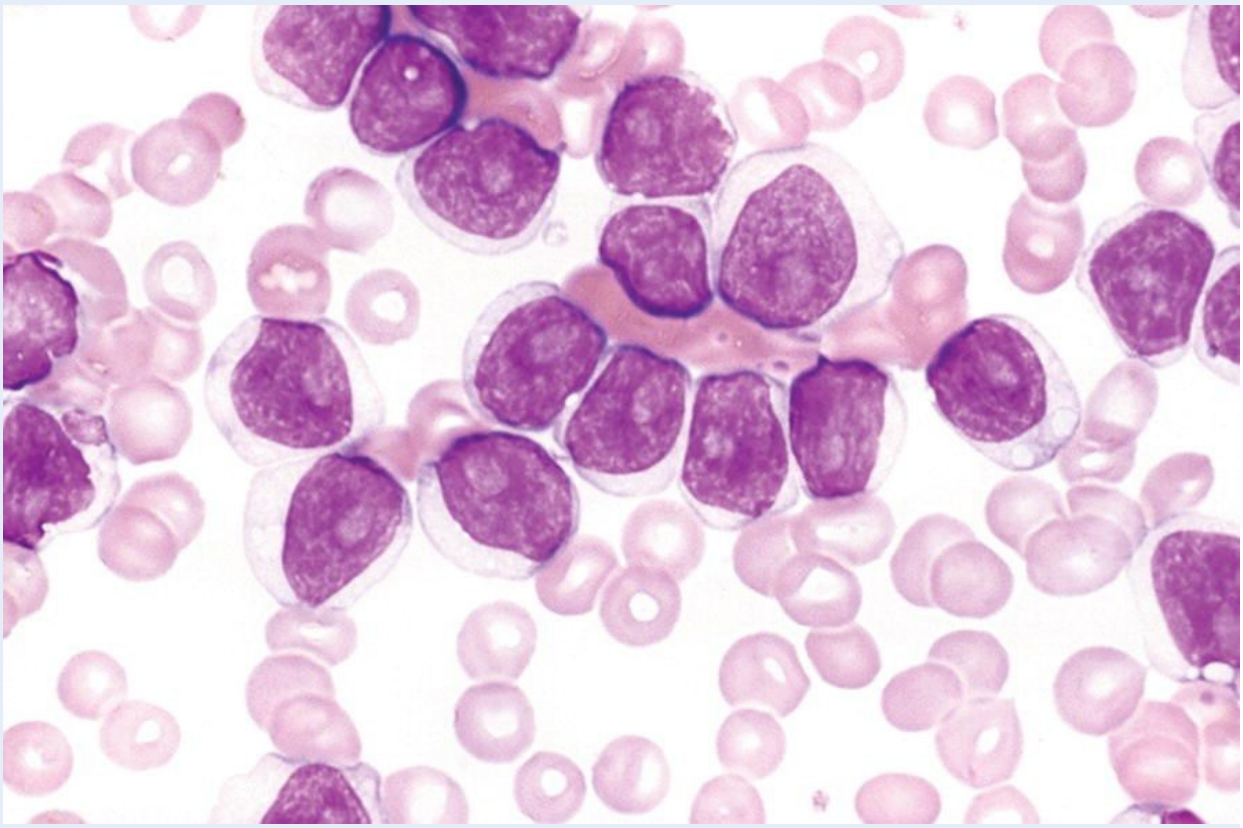

This blood smear, from a patient suffering from B-cell prolymphocytic leukemia, displays numerous large prolymphocytes whose nucleus presents a coarse chromatin network and large vesicles. (Reprinted from Mills SE, et al., eds. Sternberg's Diagnostic Surgical Pathology, 5th ed. 2010. p. 644, with permission.)

Sickle Cell Anemia

Sickle cell anemia, a hereditary disease, is the result of a point mutation in the gene that codes for hemoglobin. A single amino acid substitution of alanine replacing glutamine occurs in some individuals who are descendants of the indigenous population of tropical and subtropical regions of Africa, especially from the sub-Saharan area. Approximately 2 per 1,000 African Americans are afflicted with this disease and 10% of that population carry one copy of the gene and, therefore, are carriers of the trait but are not afflicted by the disease. The red blood cells of patients with two copies of the gene are defective and carry a reduced amount of oxygen. These erythrocytes are fragile, do not pass easily through small capillaries, and assume a sickle shape. The abnormally shaped red blood cells have deleterious effects on the kidneys, brain, bones, and spleen, among other organs. Depending on the severity of the condition, the patient's symptoms may vary from slight to severe, and in the latter case, it may result in death at an early age. Since sickle cell anemia is incurable, it is treated with avoidance of strenuous physical exertions, avoiding high altitudes, and instructing patients to seek treatment for even minor infections.

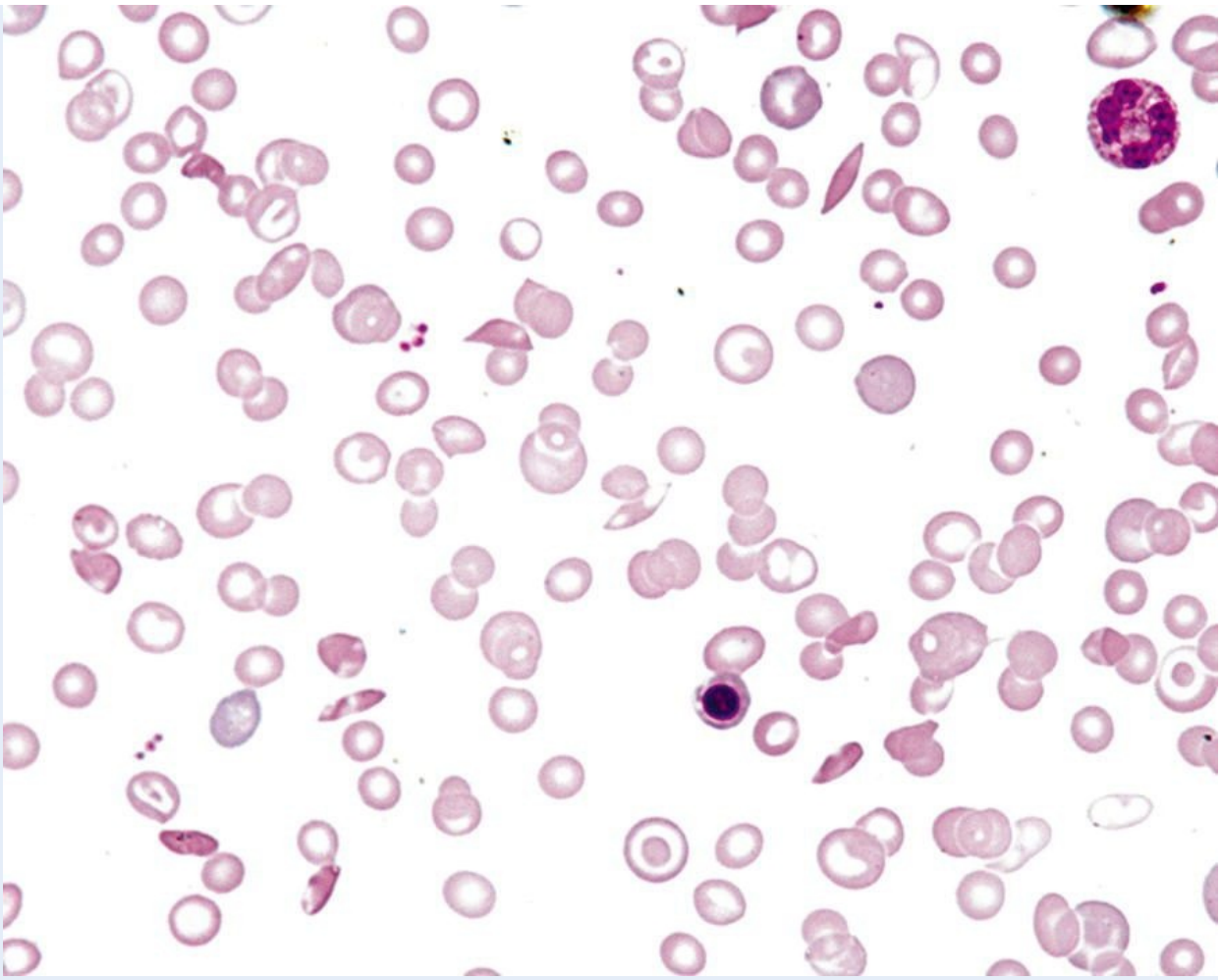

This blood smear, from a patient suffering from sickle cell anemia, displays numerous red blood cells that are distorted so that they appear spindle-shaped.

PLATE 5-1 Circulating Blood

FIGURE 1 Red Blood Cells. Human. ×1,325.

Red blood cells (*arrows*) display a central clear region that represents the thinnest area of the biconcave disc. Note that the platelets (*arrowheads*) possess a central dense region, the granulomere, and a peripheral light region, the hyalomere.

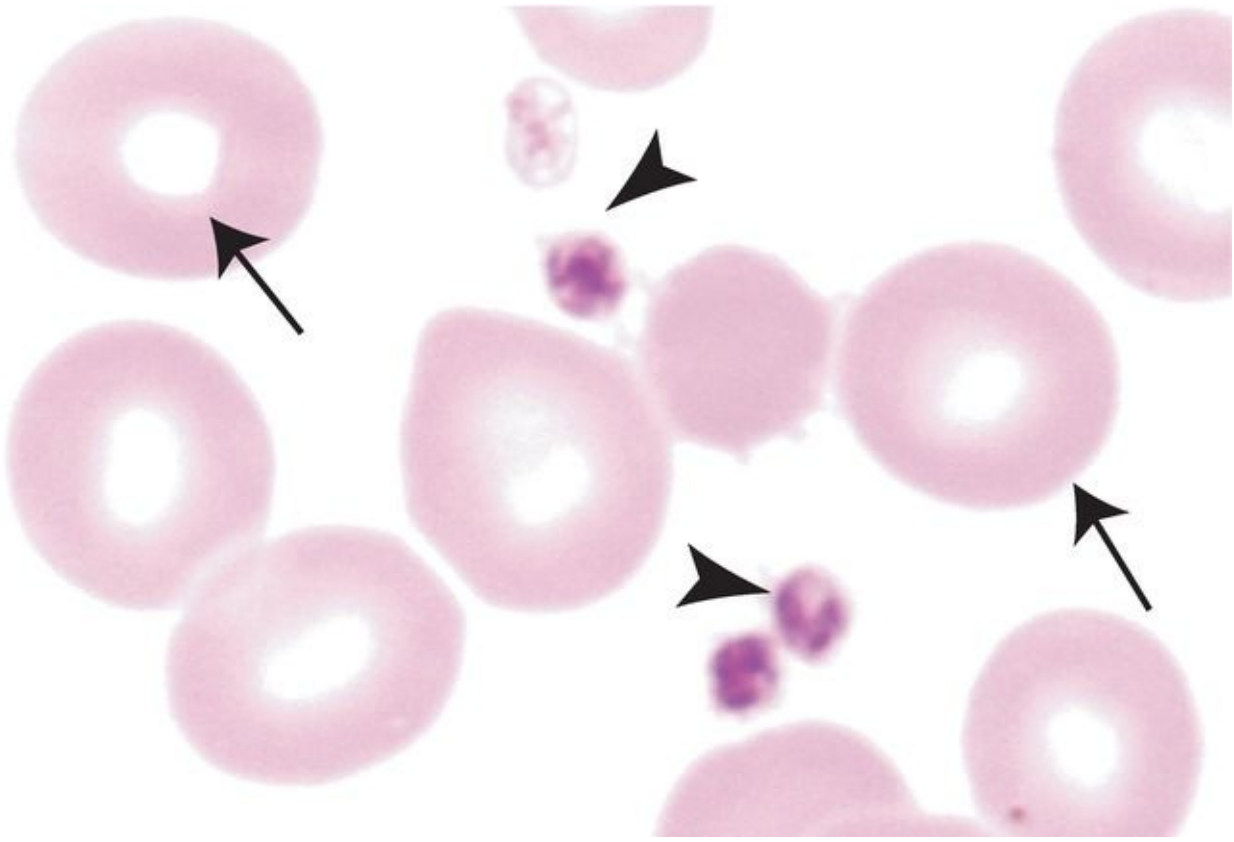

FIGURE 2 Neutrophils. Human. ×1,325.

Neutrophils display a somewhat granular cytoplasm and lobulated (*arrowheads*) nuclei.

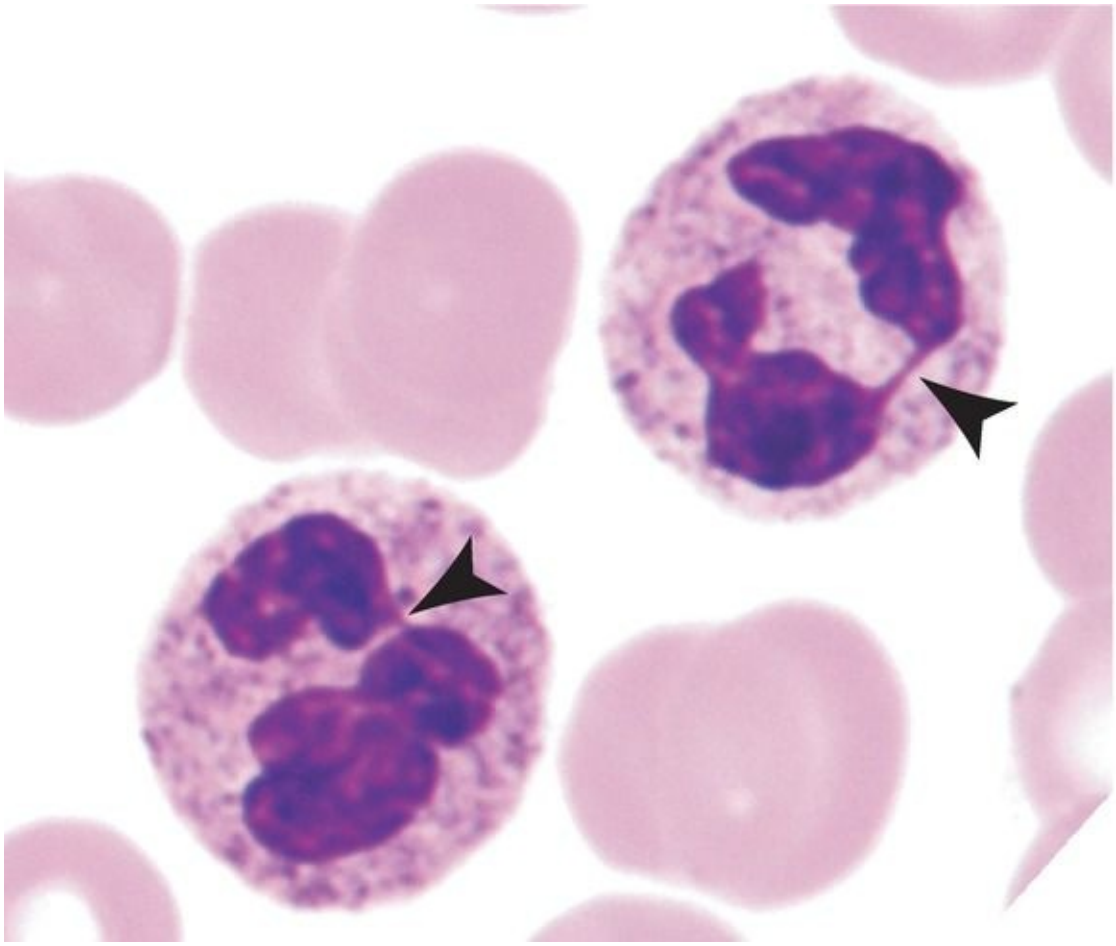

FIGURE 3 Eosinophils. Human. ×1,325.

Eosinophils are recognized by their large, pink granules and their sausage-shaped nucleus. Observe the slender connecting link (*arrowhead*) between the two lobes of the nucleus.

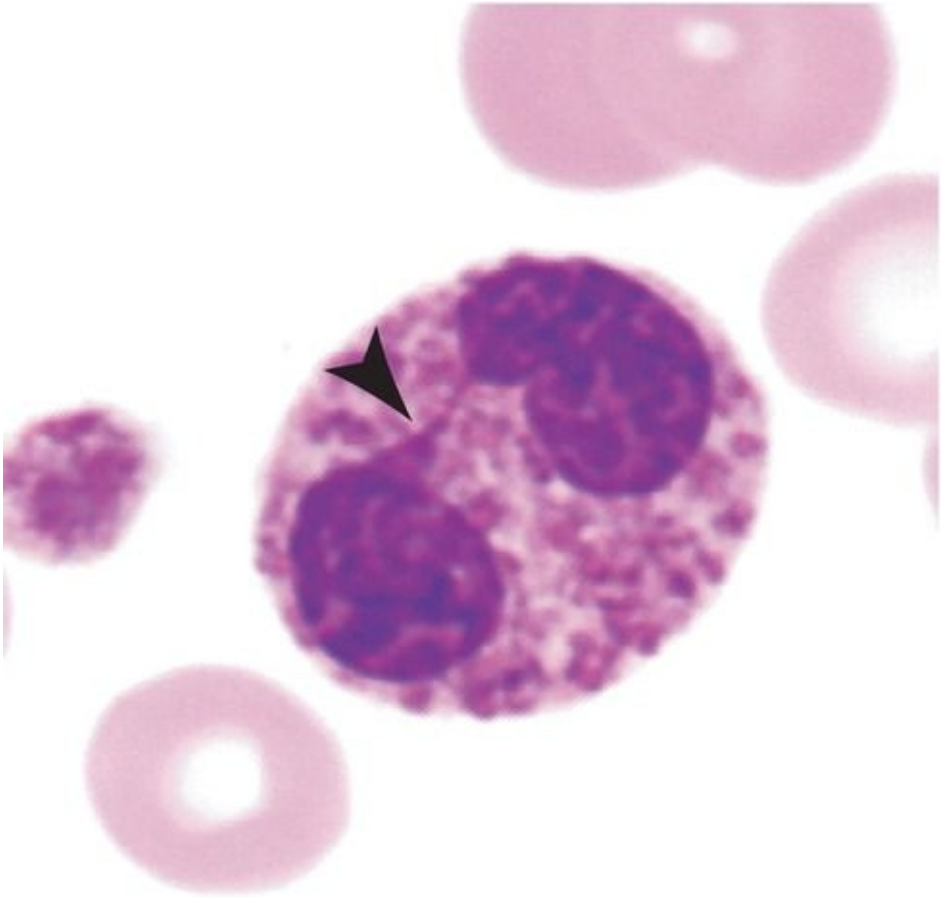

FIGURE 4 Basophils. Human. ×1,325.

Basophils are characterized by their dense, dark, large granules.

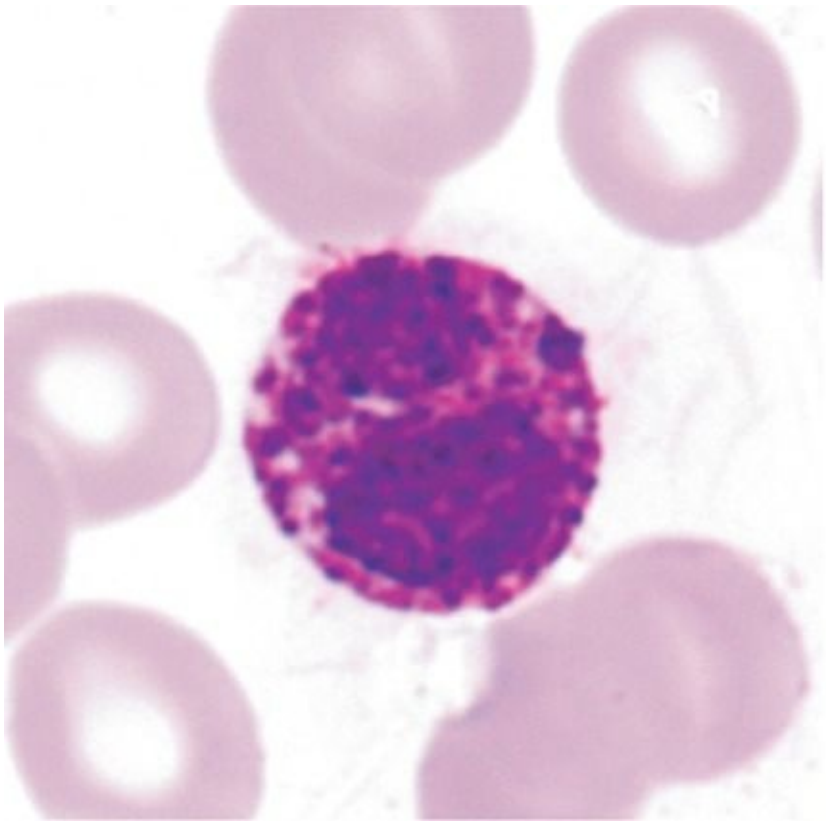

FIGURE 5 Monocytes. Human. ×1,325.

Monocytes are characterized by their large size; acentric, kidney-shaped nucleus; and lack of specific granules.

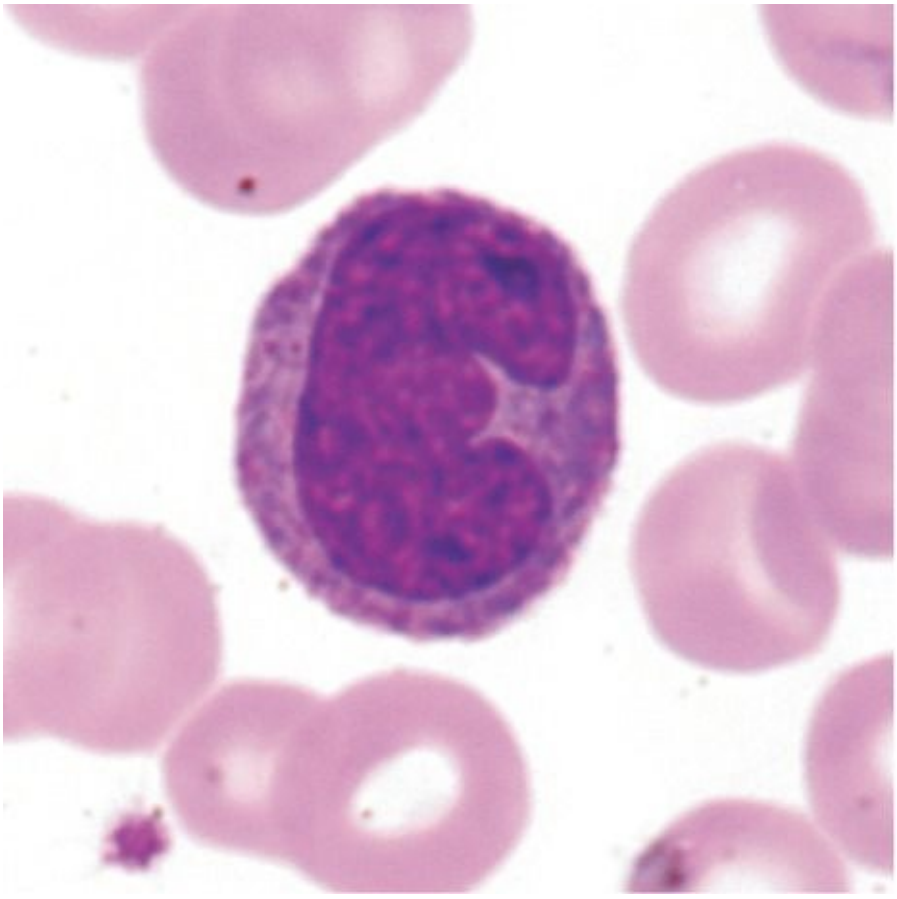

FIGURE 6 Lymphocytes. Human. ×1,325.

Lymphocytes are small cells that possess a single, large, acentrically located nucleus and a narrow rim of light blue cytoplasm.

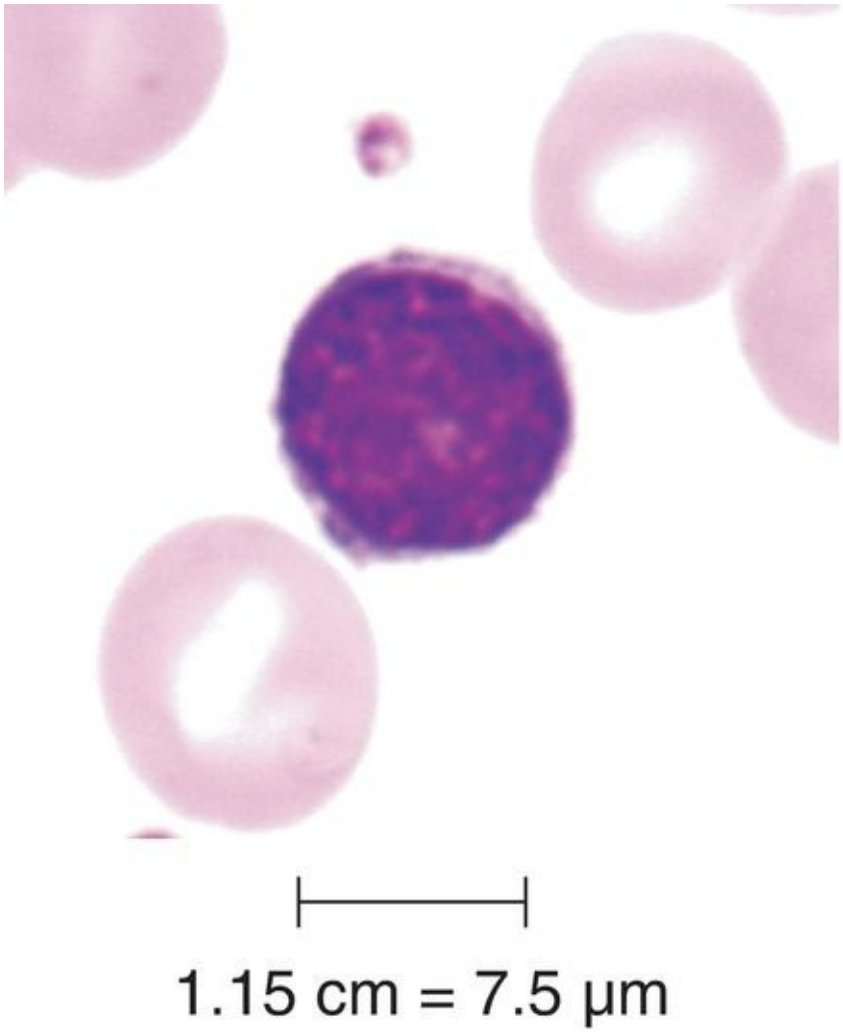

PLATE 5-2 Circulating Blood (Drawing)

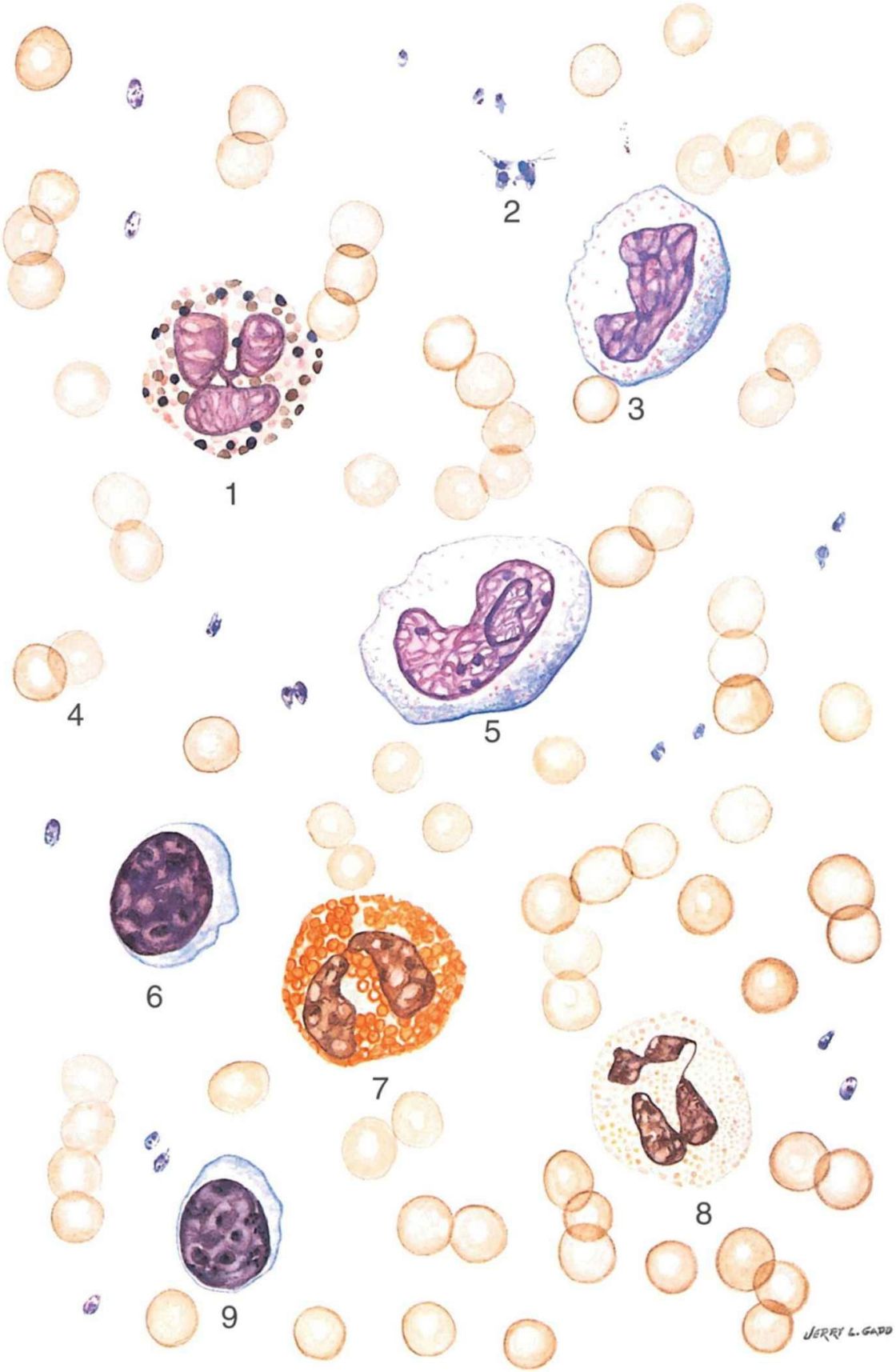
1
2
3
4
5
6
7
8
9
JERRY L. GADD

FIGURE 1

KEY

1.	Basophil	**4.**	Erythrocytes	**7.**	Eosinophil
2.	Platelets	**5.**	Monocyte	**8.**	Neutrophil
3.	Monocyte	**6.**	Lymphocyte	**9.**	Lymphocyte

PLATE 5-3 Blood and Hemopoiesis

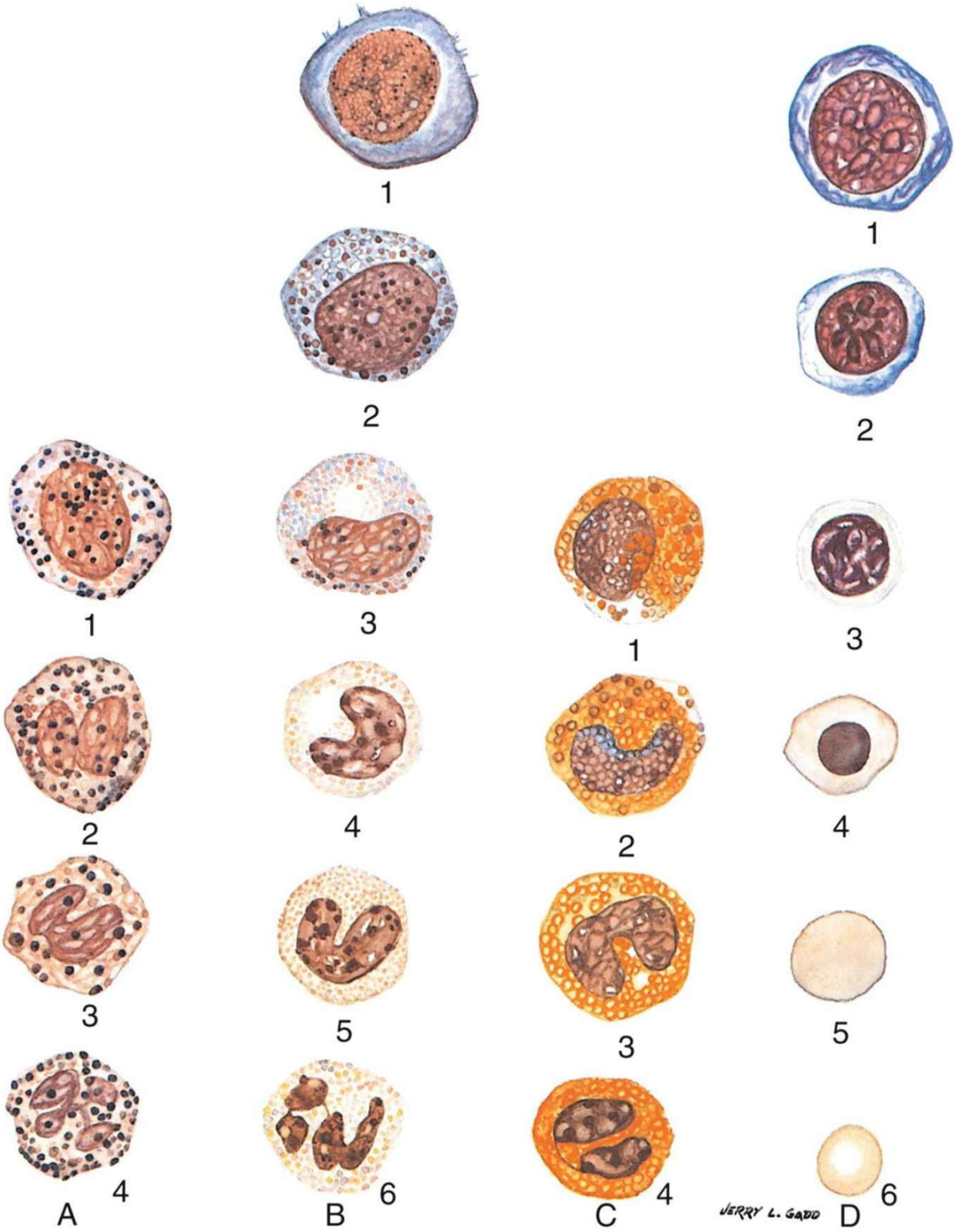

FIGURE 1

KEY

A
1. Basophilic myelocyte
2. Basophilic metamyelocyte
3. Basophil stab cell
4. Basophil

B
1. Myeloblast
2. Promyelocyte
3. Neutrophilic myelocyte
4. Neutrophilic metamyelocyte
5. Neutrophilic stab cell
6. Neutrophil

C
1. Eosinophilic myelocyte
2. Eosinophilic metamyelocyte
3. Eosinophil stab cell
4. Eosinophil

D
1. Proerythroblast
2. Basophilic erythroblast
3. Polychromatophilic erythroblast
4. Orthochromatophilic erythroblast
5. Reticulocyte
6. Erythrocyte

PLATE 5-4 Bone Marrow and Circulating Blood

FIGURE 1 Bone marrow. Human. Paraffin section. ×132.

This transverse section of a decalcified human rib displays the presence of **haversian canals** (H), **Volkmann's canals** (V), **osteocytes** (O) in their lacunae and the **endosteum** (E). The marrow presents numerous **adventitial reticular cells** (A), blood vessels, and **sinusoids** (S). Moreover, the forming blood elements are also evident as small nuclei (*arrows*). Note the large **megakaryocytes** (M), cells that are the precursors of platelets. The *boxed area* is represented in Figure 2.

FIGURE 2 Bone marrow. Human. Paraffin section. ×270.

This photomicrograph is a higher magnification of the *boxed area* of Figure 1. Observe the presence of **osteocytes** (O) in their lacunae as well as the flattened cells of the **endosteum** (E). The endothelial lining of the sinusoids (*arrows*) are clearly evident, as are the numerous cells that are in the process of hemopoiesis. Two large **megakaryocytes** (M) are also discernible.

FIGURE 3 Blood smear. Human. Wright stain. ×270.

This normal blood smear presents **erythrocytes** (R), **neutrophils** (N), and **platelets** (P). The apparent holes in the centers of the erythrocytes represent the

thinnest areas of the biconcave discs. Note that the erythrocytes far outnumber the platelets, and they in turn are much more numerous than the white blood cells. Since neutrophils constitute the highest percentage of white blood cells, they are the ones most frequently encountered of the white blood cell population.

FIGURE 4 Bone marrow smear. Human. Wright stain. ×270.

This normal bone marrow smear presents forming blood cells as well as **erythrocytes** (R) and **platelets** (P). In comparison with a normal peripheral blood smear (Figure 3), marrow possesses many more nucleated cells. Some of these are of the erythrocytic series (*arrows*), whereas others are of the granulocytic series (*arrowheads*).

KEY

A	Adventitial reticular cell	**M**	Megakaryocyte	**R**	Erythrocyte
BV	Blood vessel	**N**	Neutrophil	**S**	Sinusoid
E	Endosteum	**O**	Osteocyte	**V**	Volkmann's canal
H	Haversian canal	**P**	Platelet		

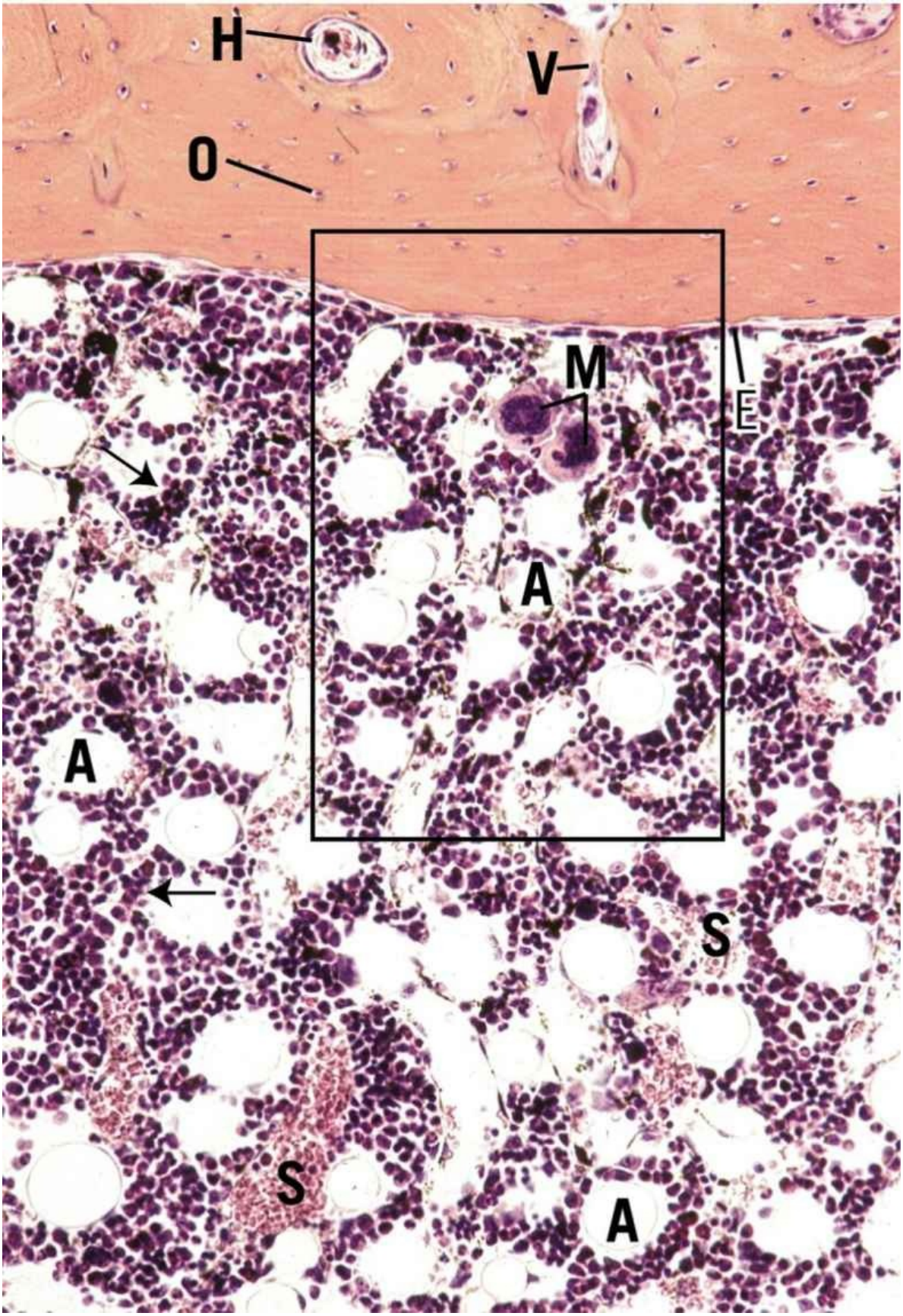
H
V
O
M
E
A
A
S
S
A

FIGURE 1

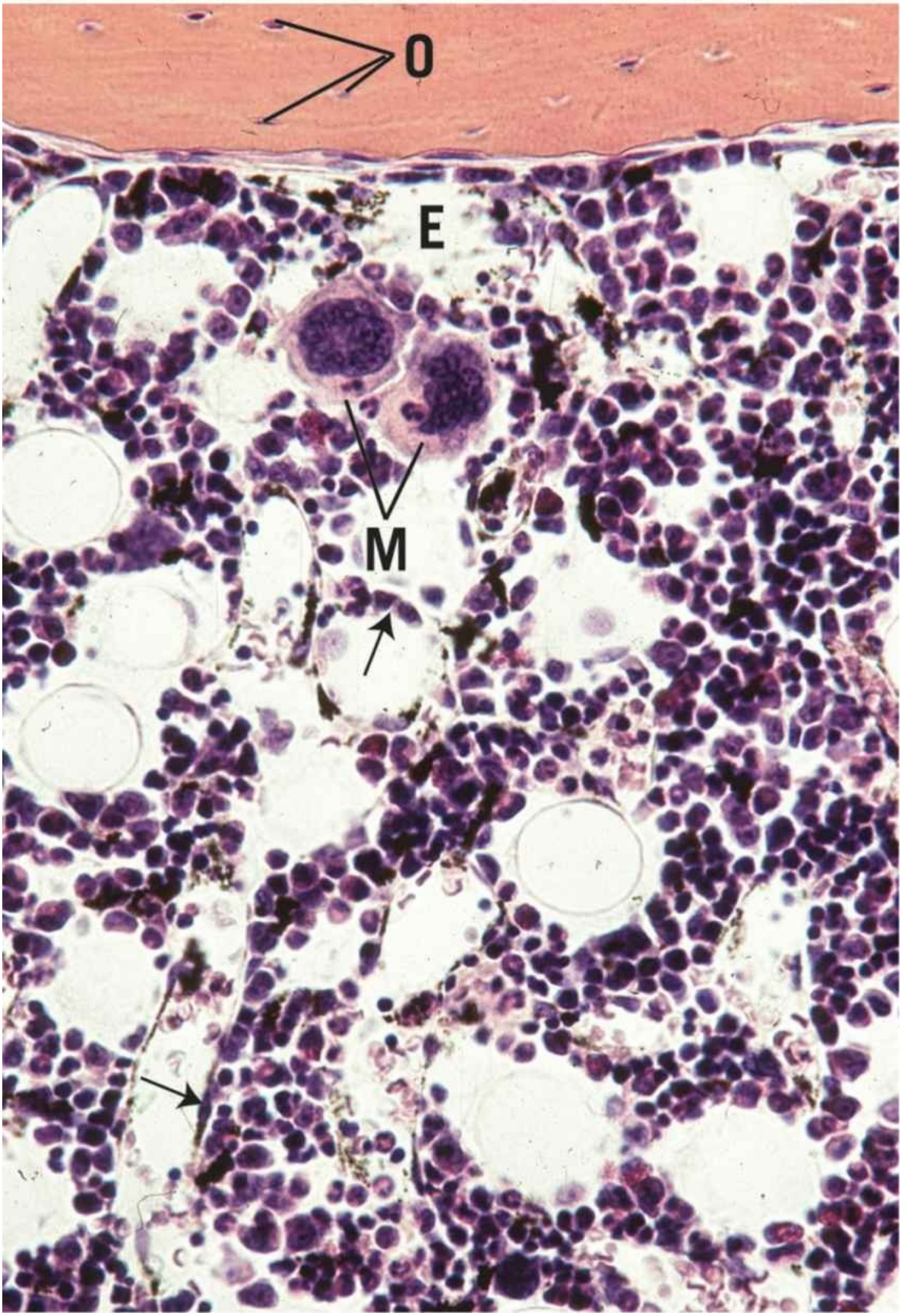
O
E
M

FIGURE 2

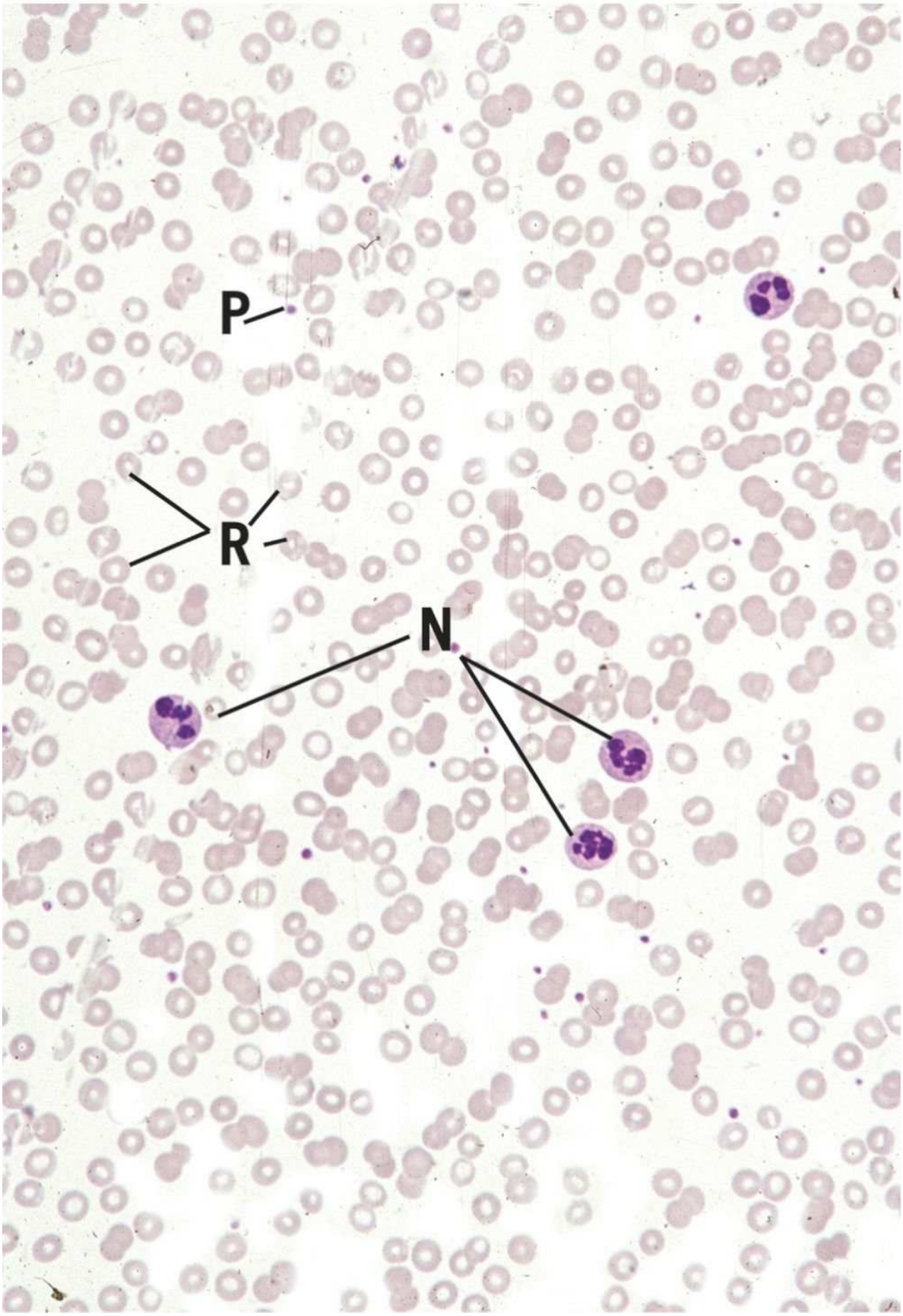
P
R
N

FIGURE 3

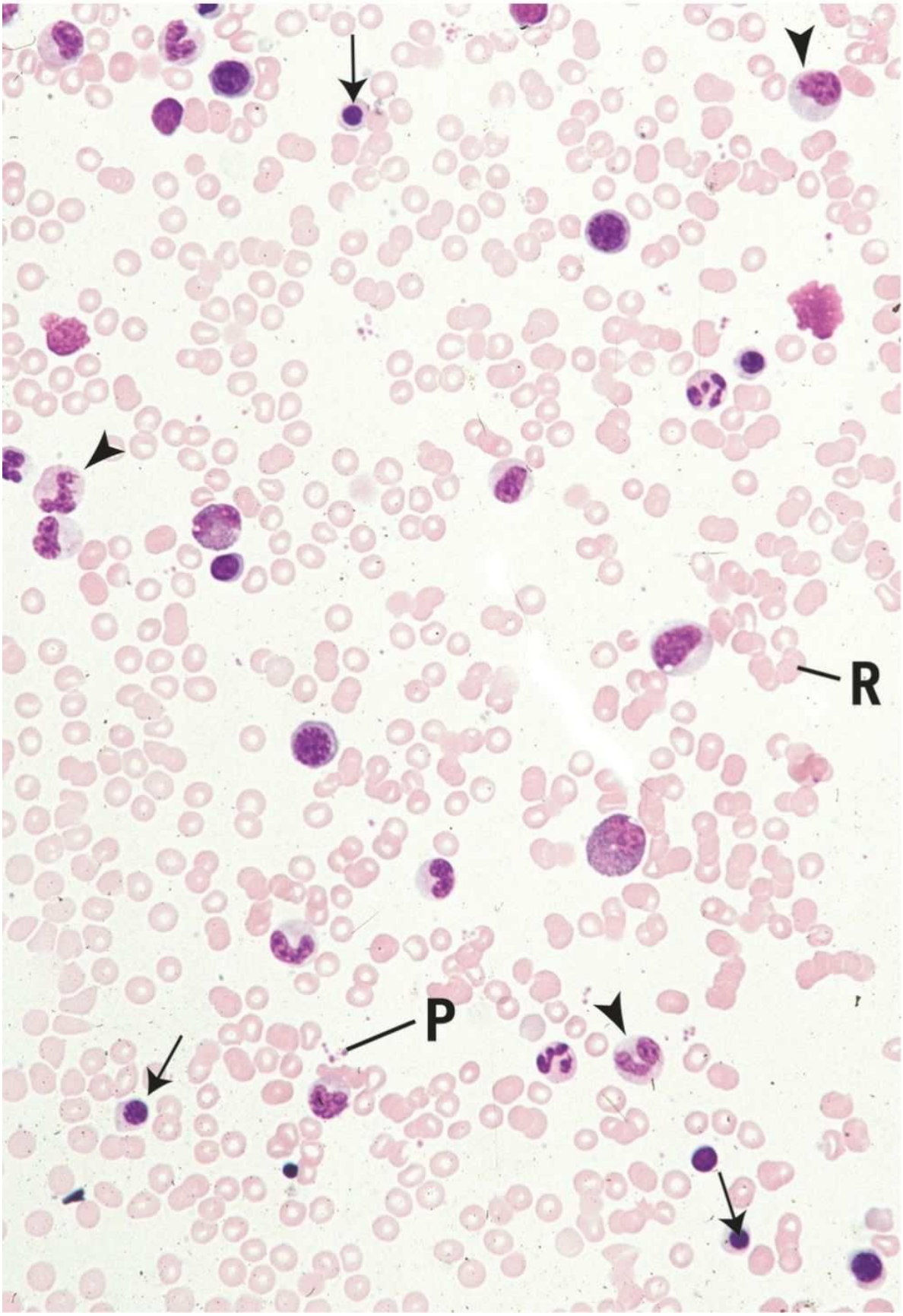
R
P

FIGURE 4

PLATE 5-5 Erythropoiesis

FIGURE 1 Human marrow smear. ×1,325.

Proerythroblast.

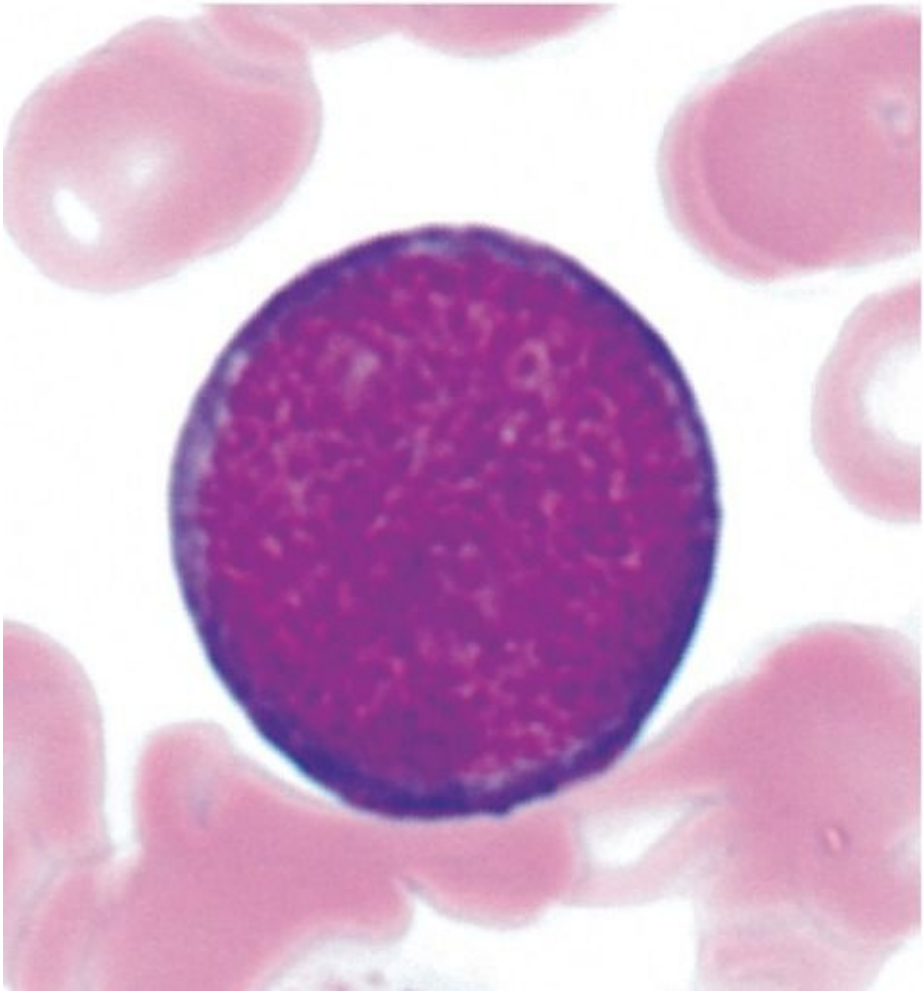

FIGURE 2 Human marrow smear. ×1,325.

Basophilic erythroblast.

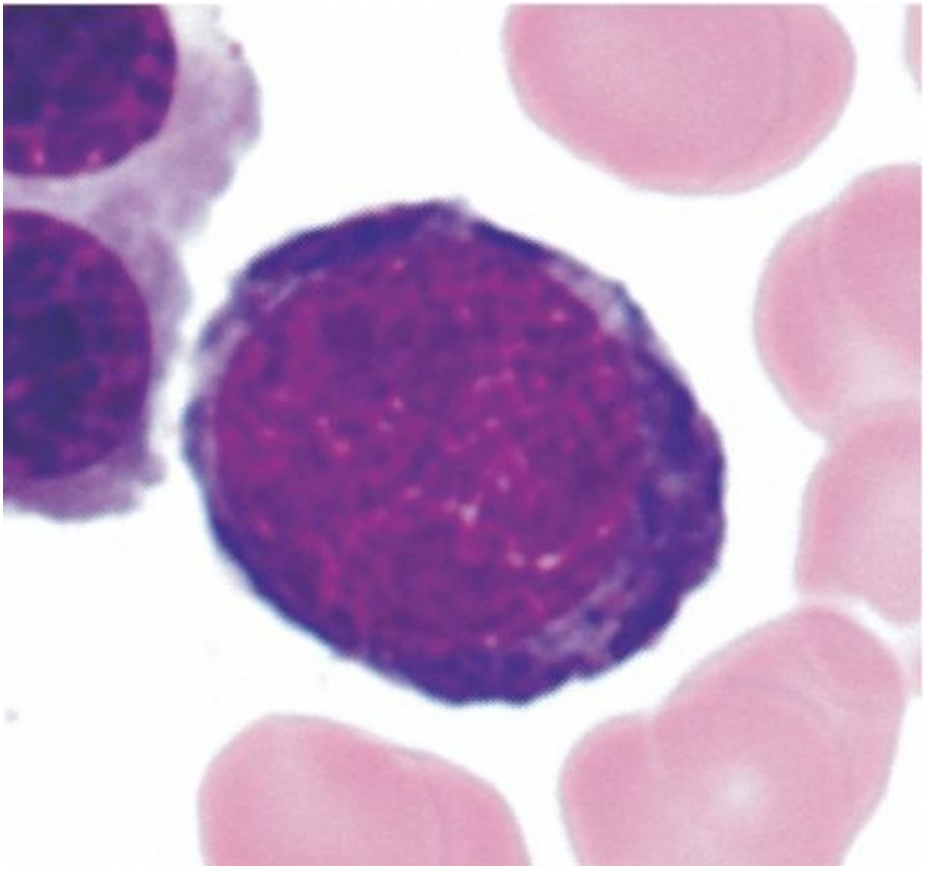

FIGURE 3 Human marrow smear. ×1,325.

Polychromatophilic erythroblast.

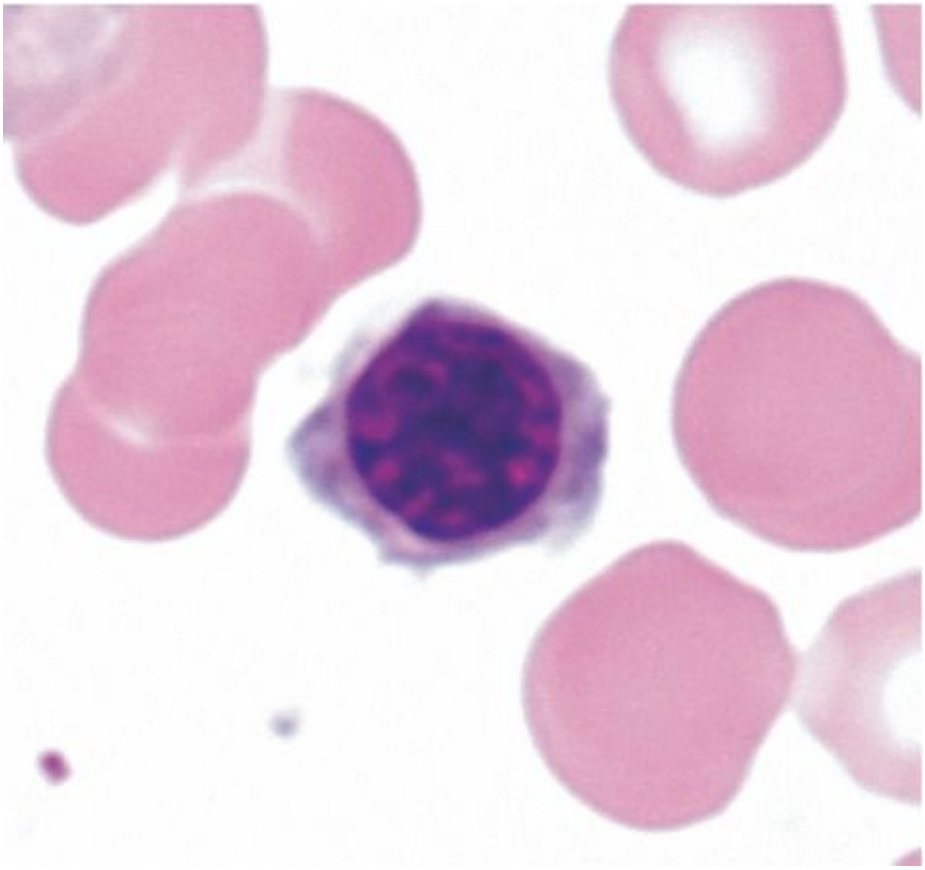

FIGURE 4 Human marrow smear. ×1,325.

Orthochromatophilic erythroblast.

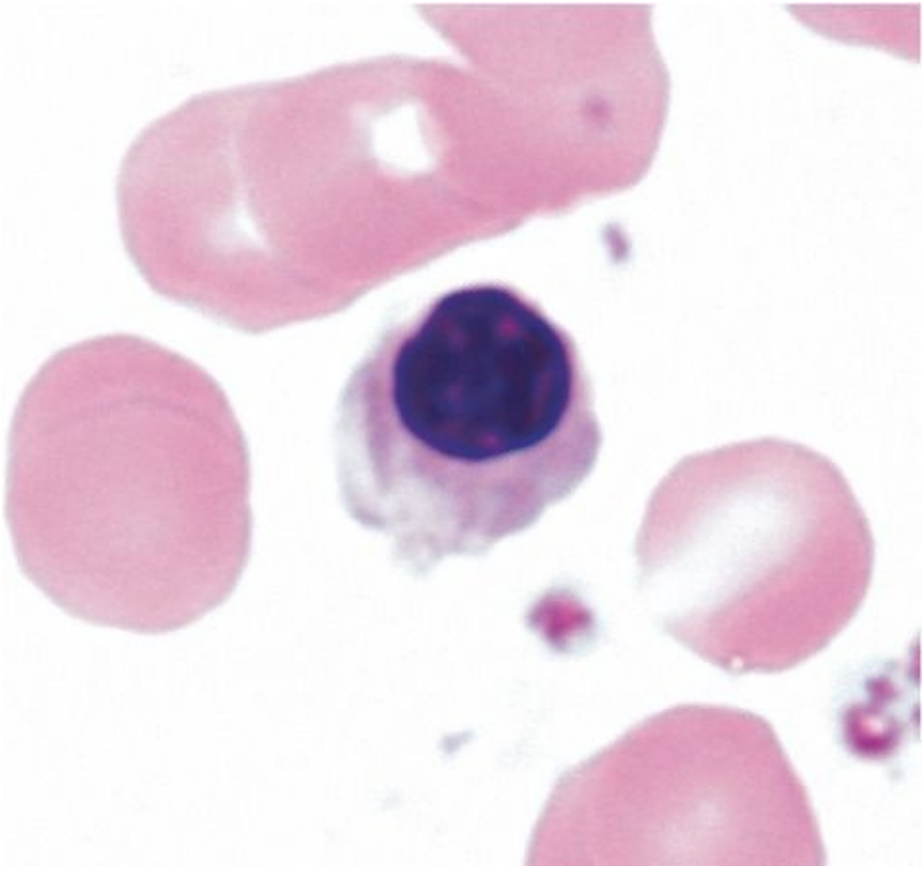

FIGURE 5 Human marrow smear. Methylene blue stain. ×1,325.

Reticulocyte.

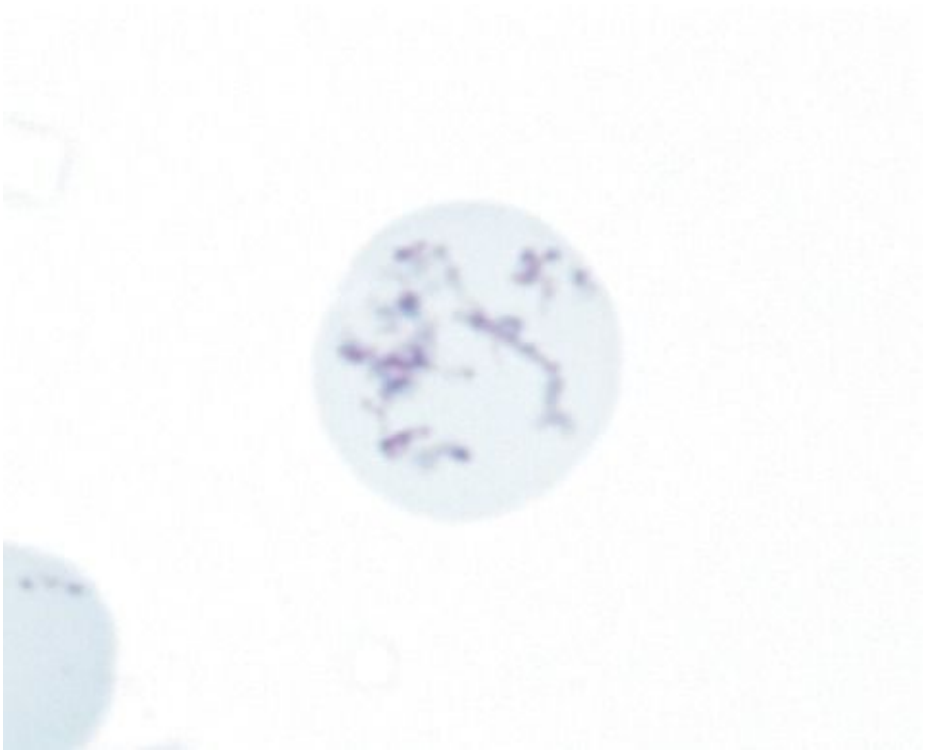

FIGURE 6 Human marrow smear. ×1,325.

Erythrocyte.

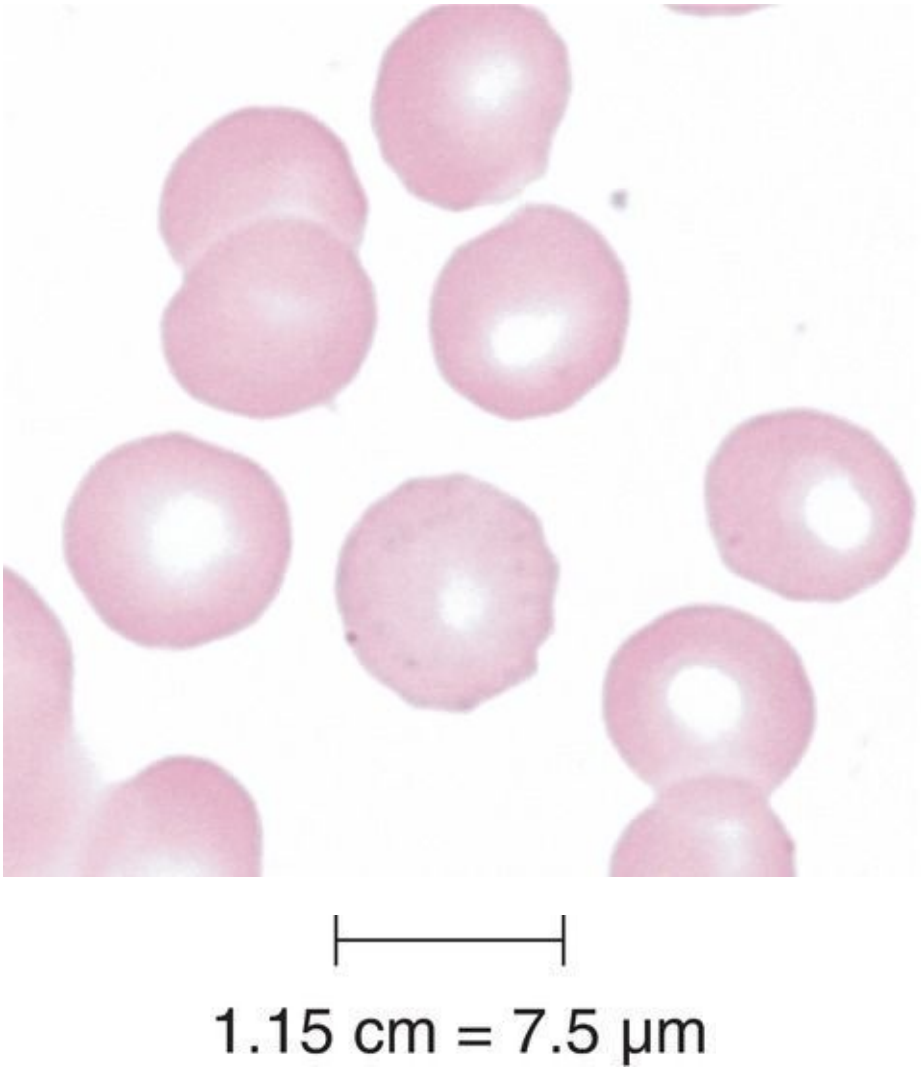

PLATE 5-6 Granulocytopoiesis

FIGURE 1 Myeloblast. Human bone marrow smear. ×1,325.

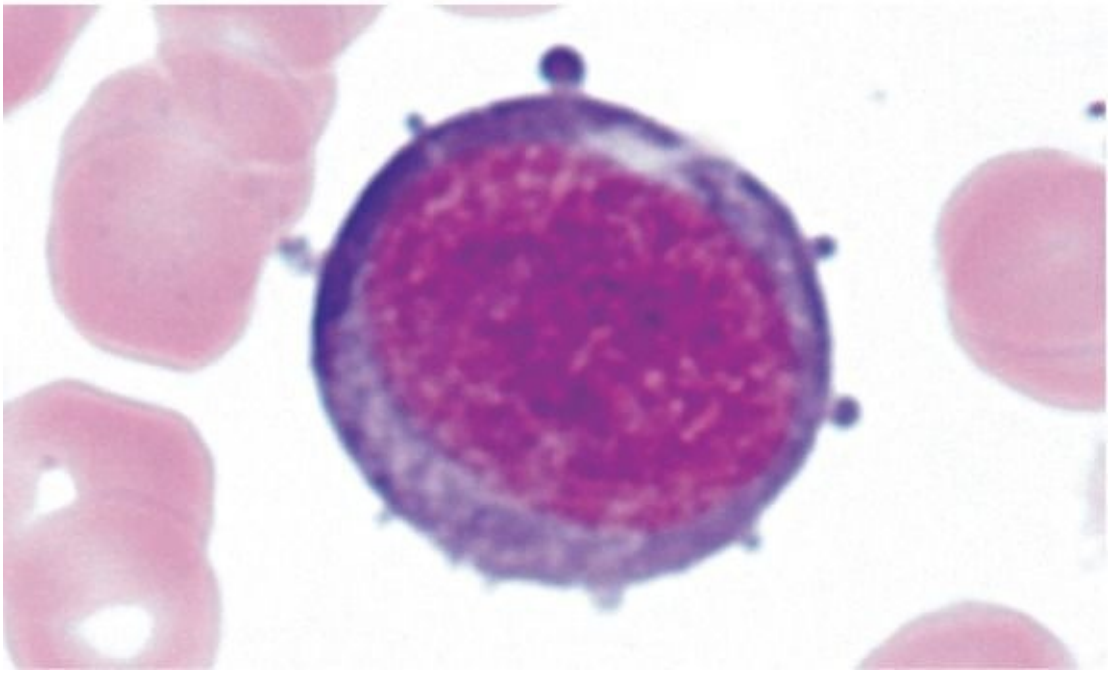

FIGURE 2 Promyelocyte. Human bone marrow smear. ×1,325.

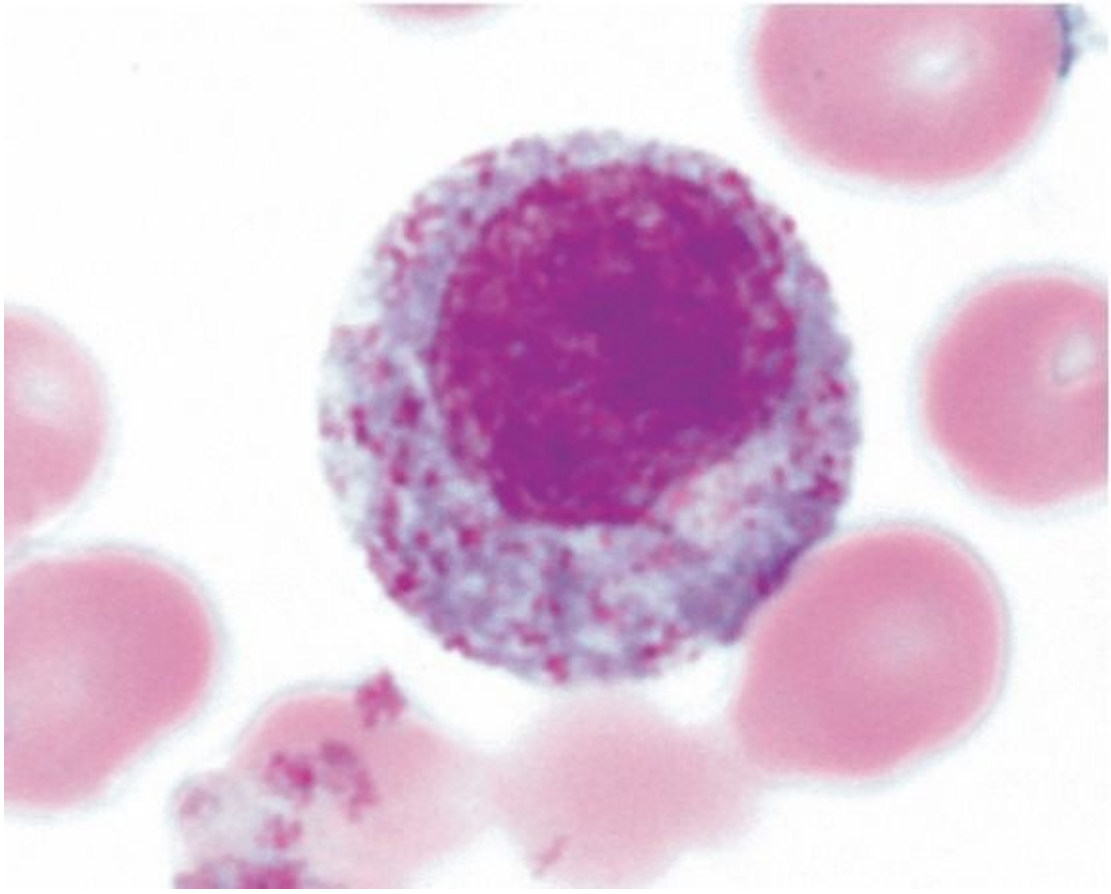

FIGURE 3a Eosinophilic myelocyte. Human bone marrow smear. ×1,325.

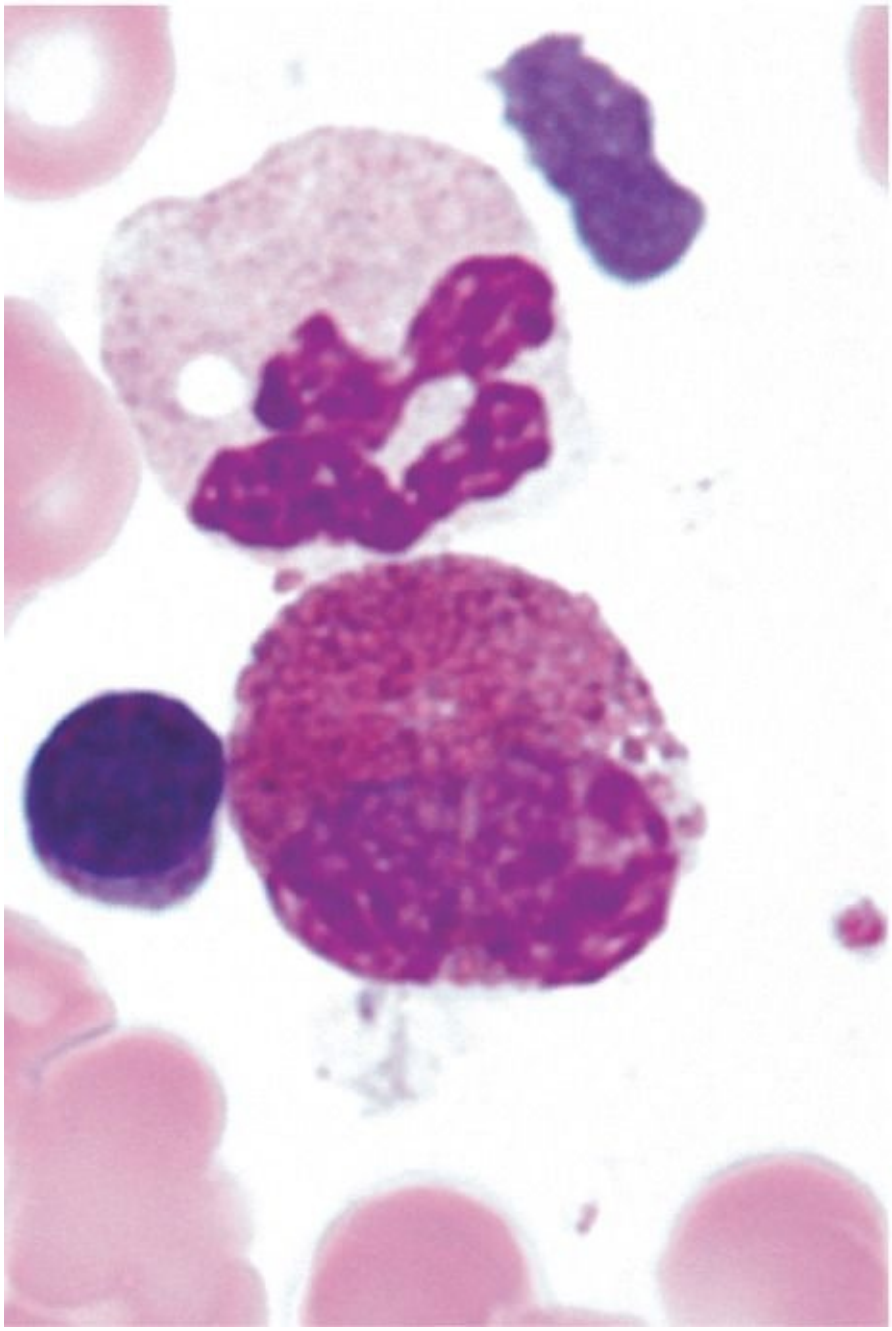

FIGURE 3b Neutrophilic myelocyte. Human bone marrow smear. ×1,325.

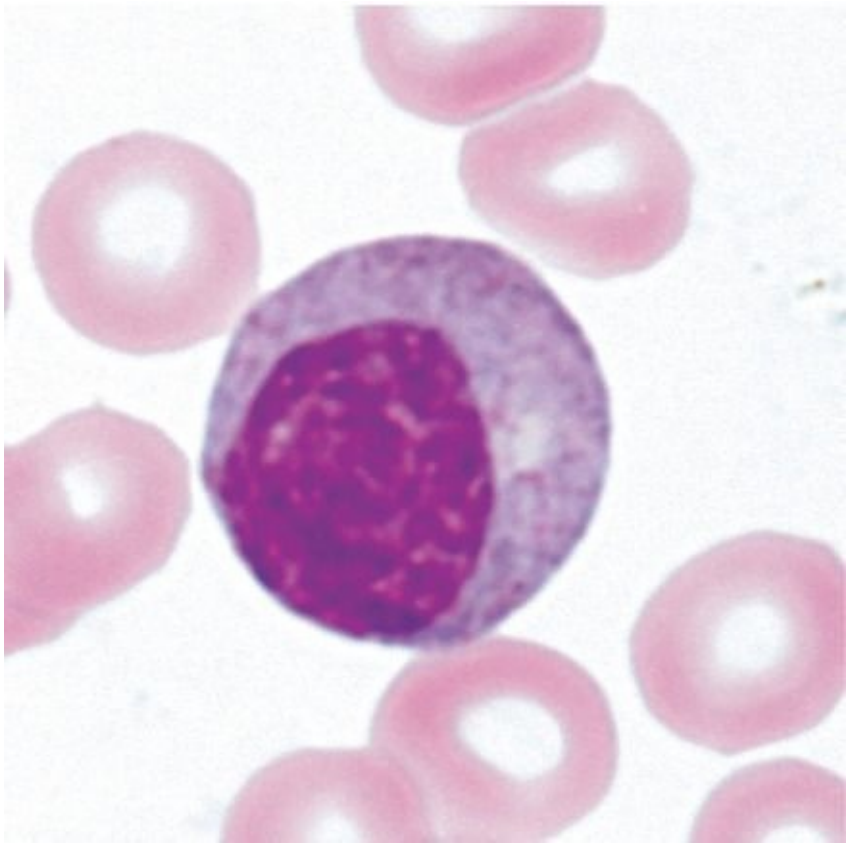

FIGURE 4a Eosinophilic metamyelocyte. Human bone marrow smear. ×1,325.

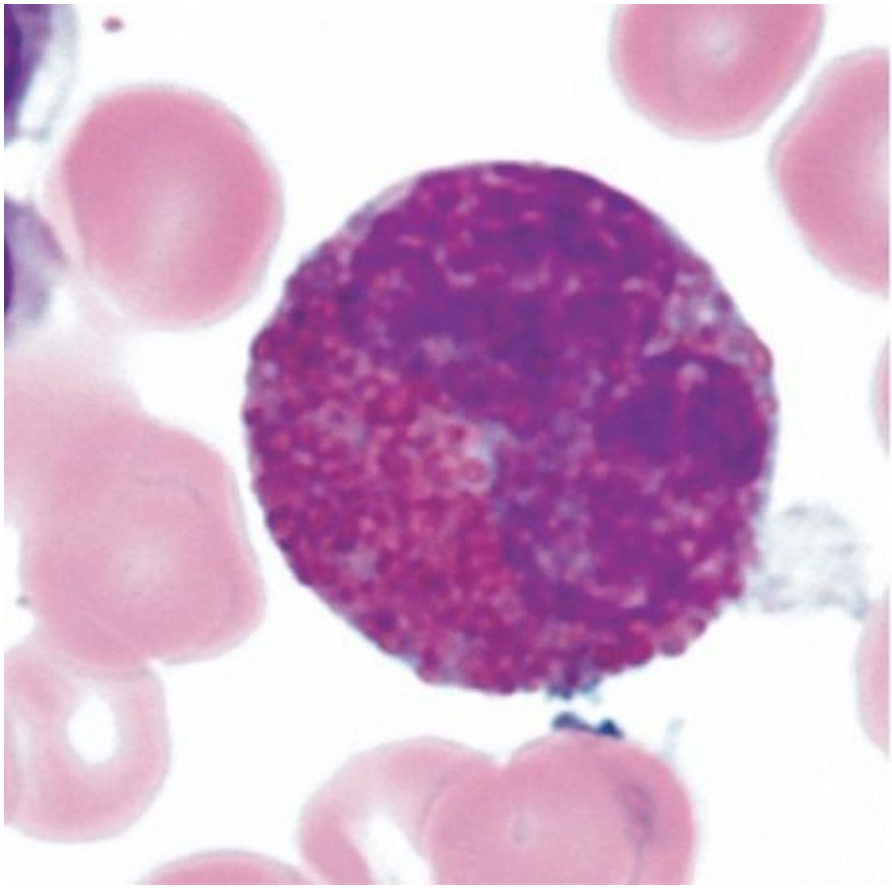

FIGURE 4b Neutrophilic metamyelocyte. Human bone marrow smear. ×1,325.

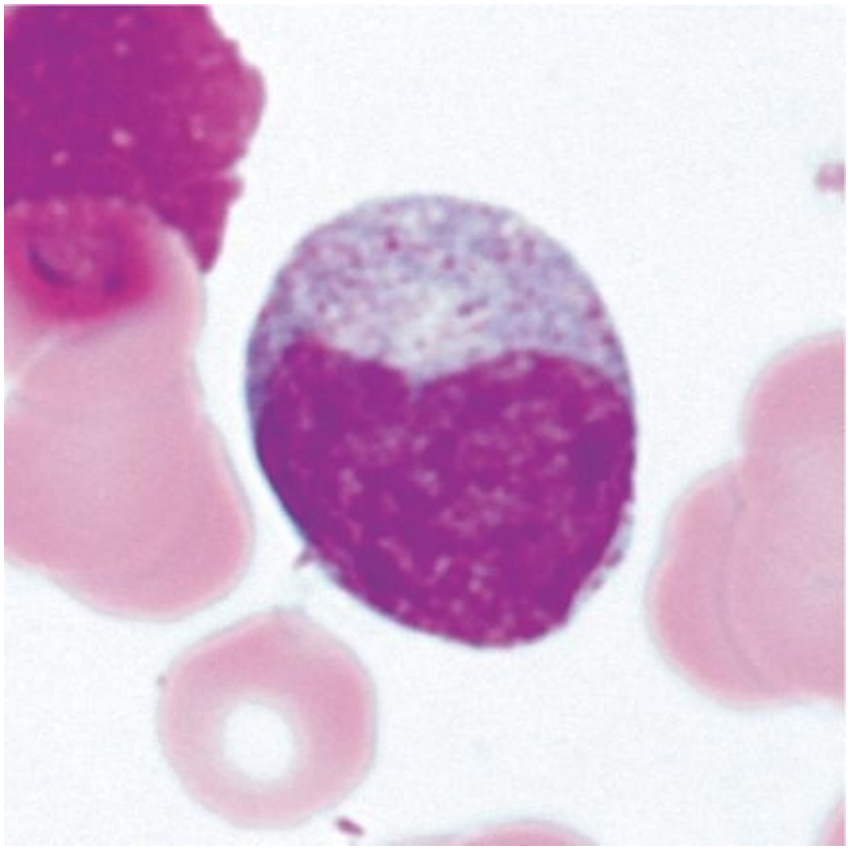

FIGURE 5a Eosinophilic stab cell. Human bone marrow smear. ×1,325.

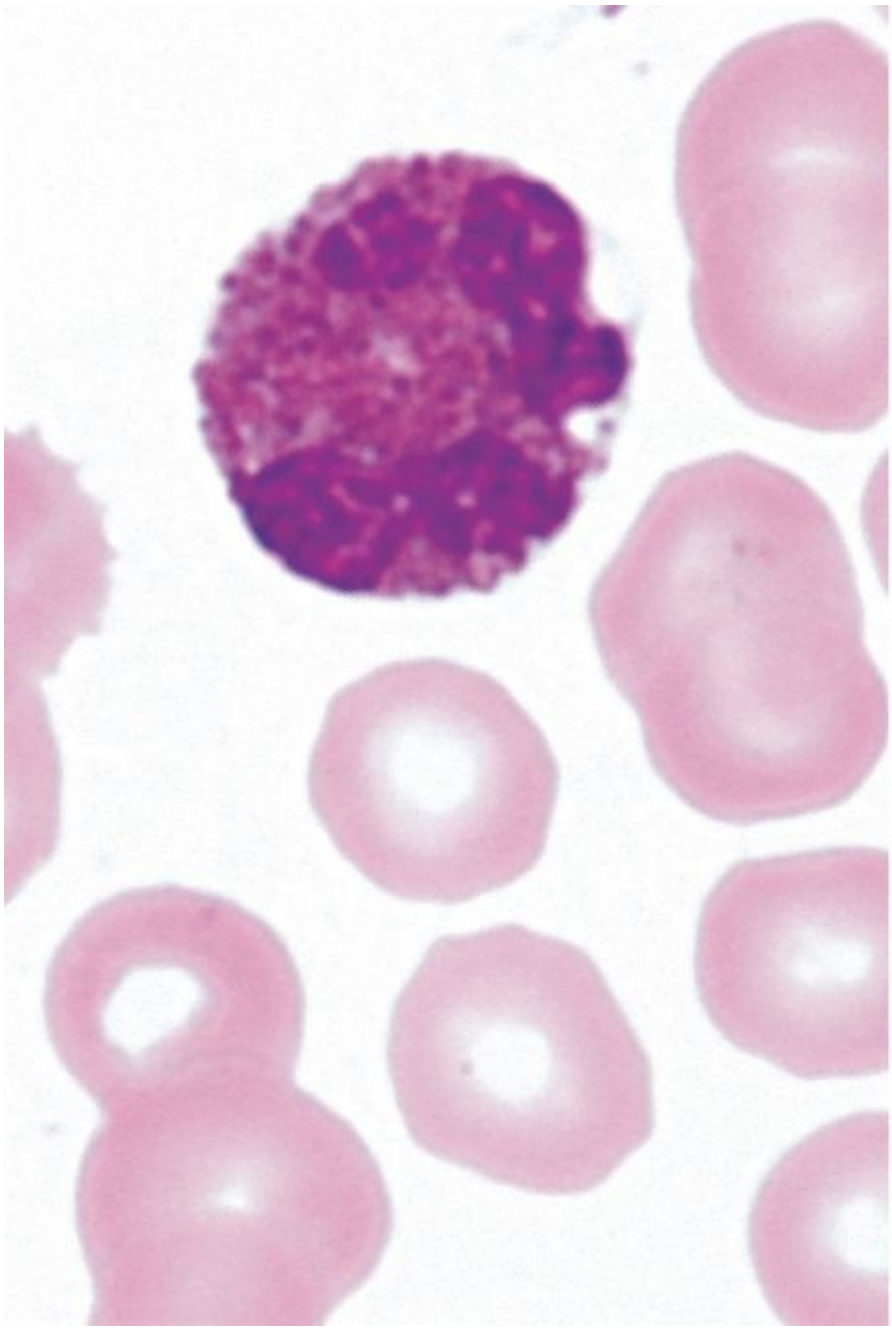

FIGURE 5b Neutrophilic stab cell. Human bone marrow smear. ×1,325.

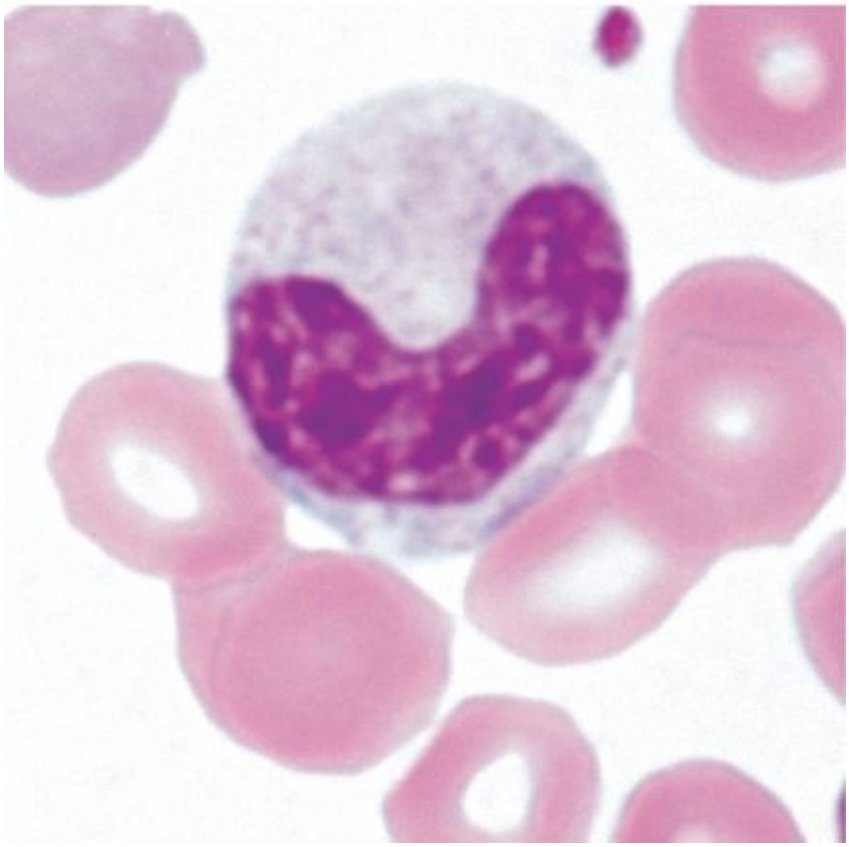

FIGURE 6 Neutrophil. Human bone marrow smear. ×1,325.

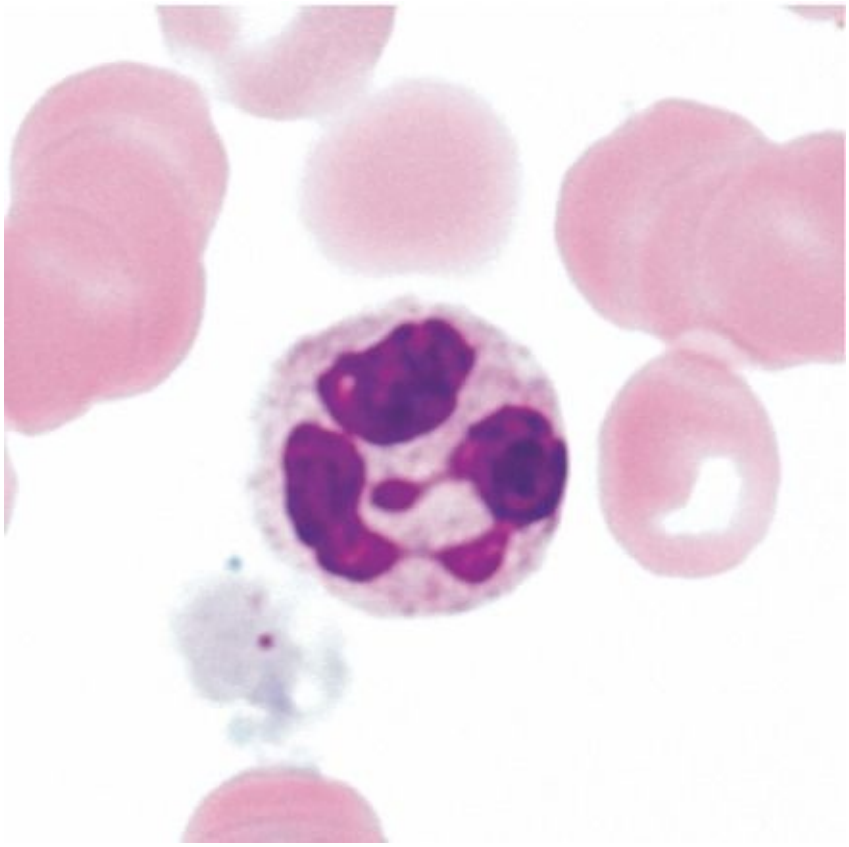

Selected Review of Histologic Images

REVIEW PLATE 5-1

FIGURE 1 Blood smear. Human. Wright's stain. ×540.

This blood smear from a healthy individual demonstrates the presence of numerous **red blood cells** (RBC) and **platelets** (*arrows*) as well as the less abundant **lymphocytes** (L) and even fewer **eosinophils** (Eo) present in circulating blood.

FIGURE 2 Blood smear. Human. Wright's stain. ×540.

This blood smear from a healthy individual demonstrates the copious amount of **erythrocytes** (RBC), plentiful platelets (not labeled), **neutrophils** (N), and **lymphocytes** (L).

FIGURE 3 Blood smear. Human. Wright's stain. ×540.

This blood smear from a healthy individual demonstrates the presence of **red blood cells** (RBC), **platelets** (*arrows*), as well as a **neutrophil** (N) and the much larger **monocyte** (M). Observe that the monocyte resembles a lymphocyte but is much larger and has an indented nucleus.

FIGURE 4 Bone marrow smear. Human. Wright's stain. ×540.

This bone smear from a healthy individual demonstrates the presence an abundance of erythrocytes (not labeled) as well as clusters of **platelets** (*arrow*). Note that the obvious difference between the bone marrow smear and the circulating blood smear is that bone marrow displays many more nucleated leukocytes in various stages of development. A **lymphocyte** (L), **neutrophilic myelocyte** (NM), **polychromatophilic erythroblast** (PE), and **orthochromatophilic erythroblast** (OE) are shown.

KEY

Eo	Eosinophil	**N**	neutrophil	**PE**	polychromatic erythroblast
L	lymphocyte	**NM**	neutrophilic myelocyte	**RBC**	red blood cell (erythrocyte)
M	monocyte	**OE**	orthochromatic erythroblast		

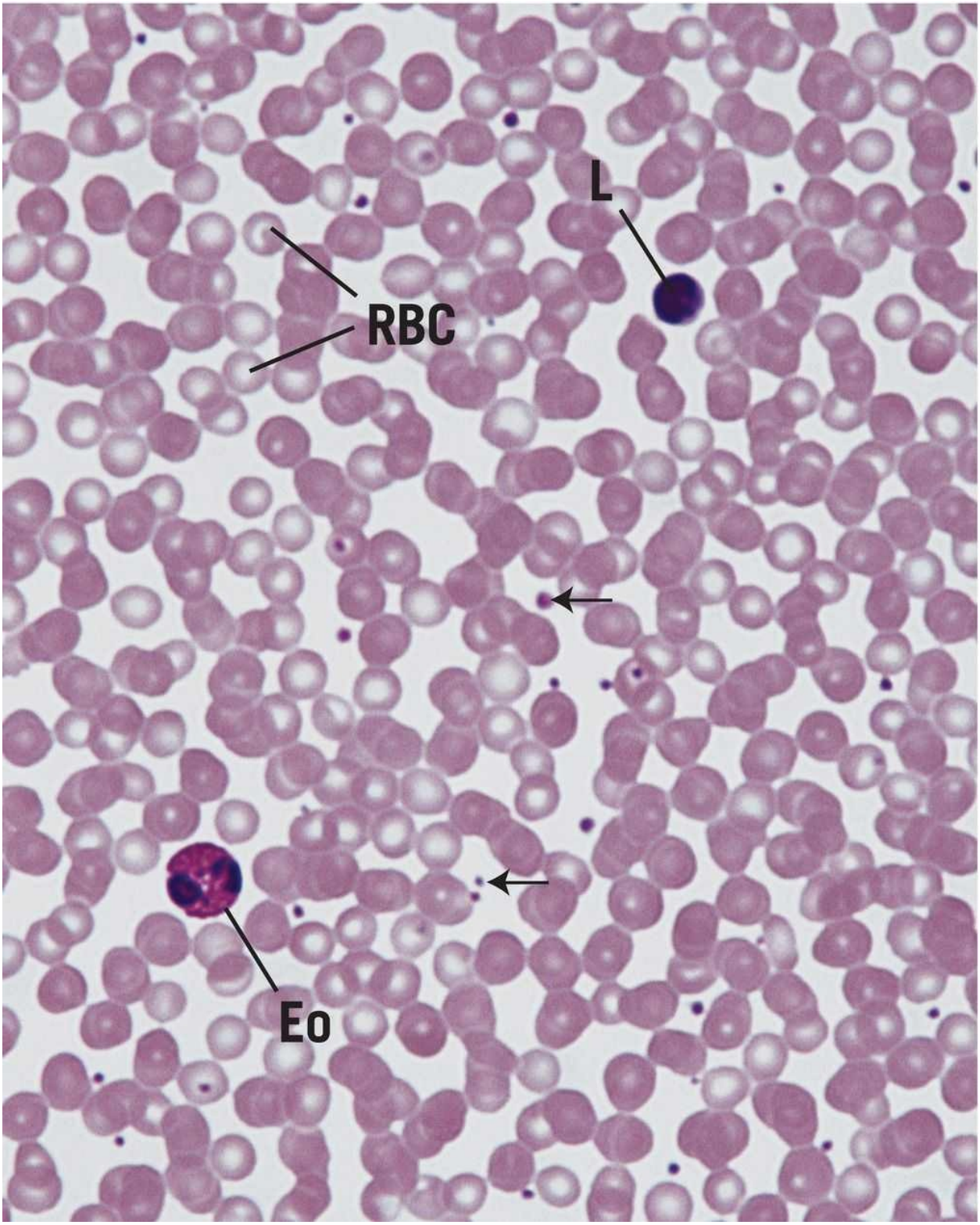

FIGURE 1

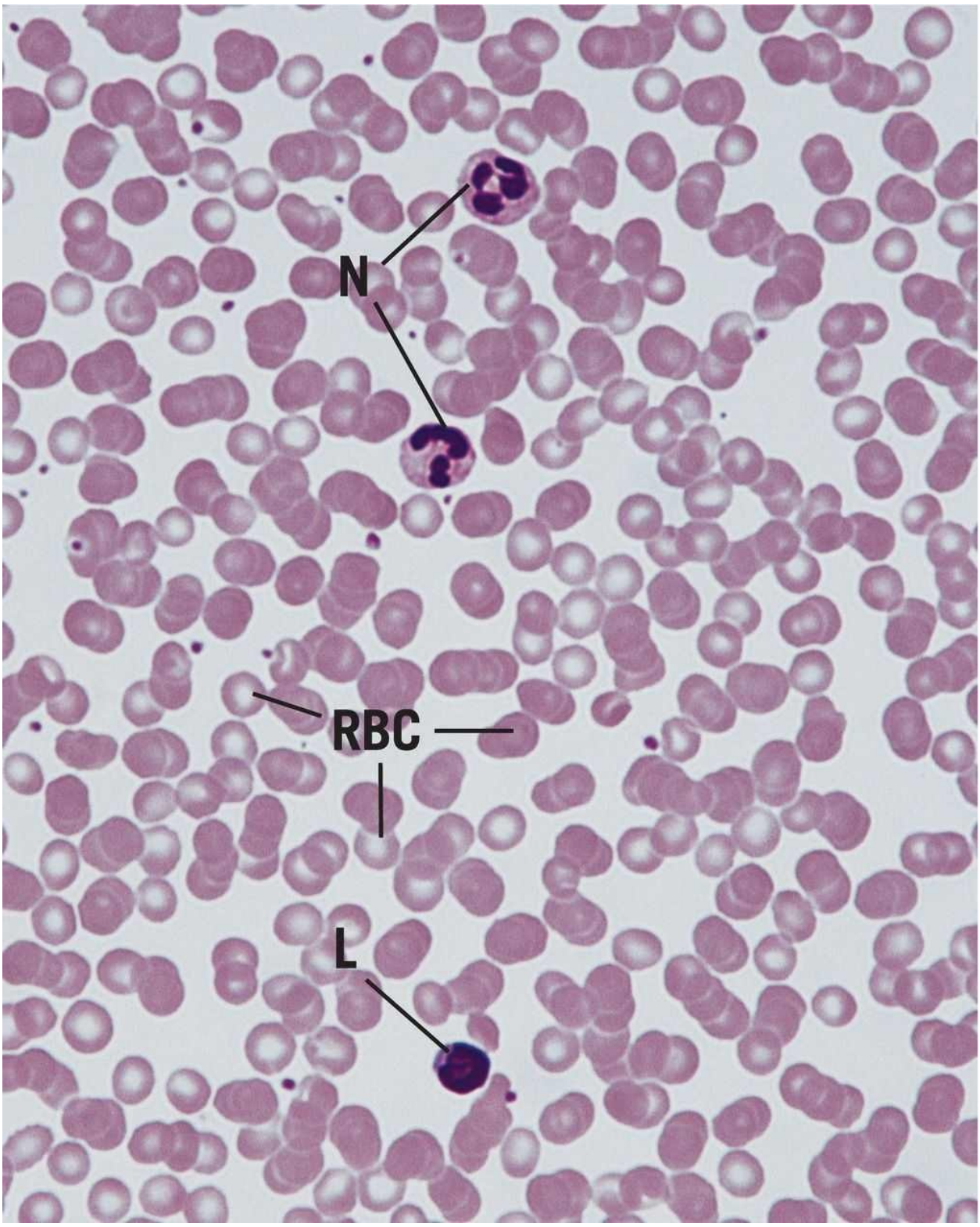

FIGURE 2

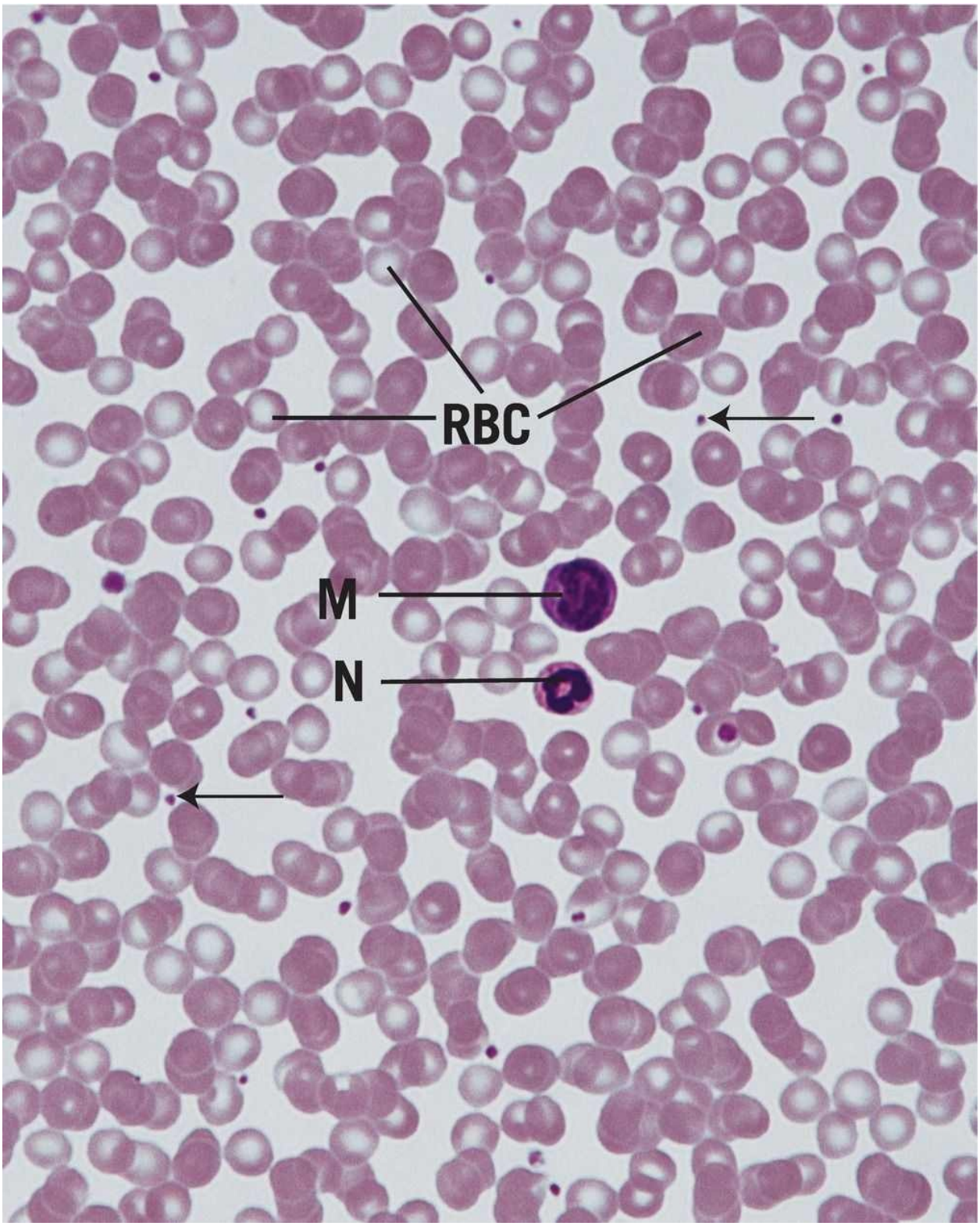

FIGURE 3

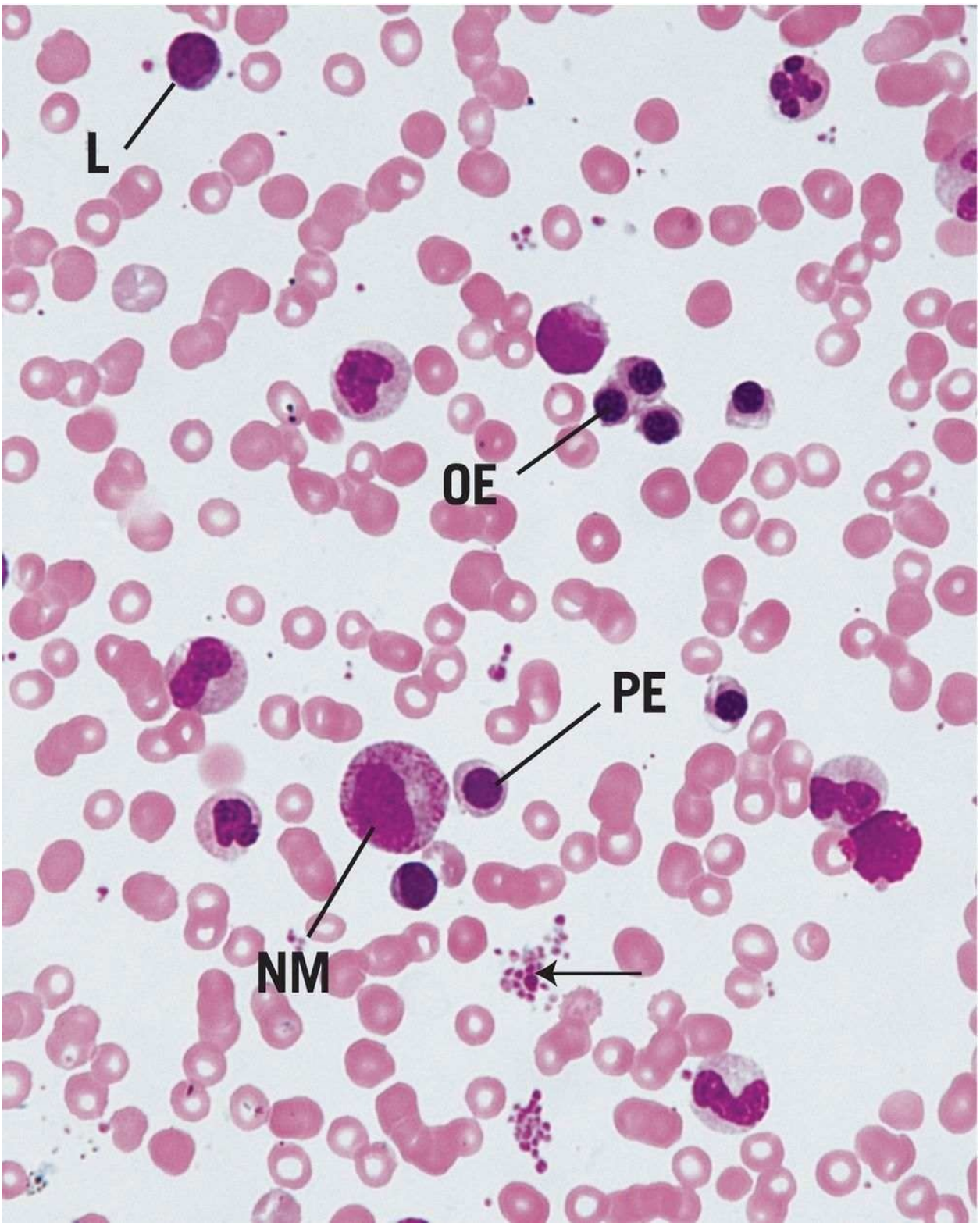

FIGURE 4

REVIEW PLATE 5-2

FIGURE 1 Erythrocytes and platelets. Electron microscopy. ×5,600.

This electron micrograph of circulating blood displays both **erythrocy**tes (RBC) and **platelets** (*arrows*). Note that the red blood cells are mostly homogeneous in appearance, whereas the platelets possess various vesicles. (Courtesy of Dr. Zulmarie Franco.)

FIGURE 2 Lymphocyte and erythrocytes. Electron microscopy. ×5,600.

This electron micrograph of circulating blood displays both **erythrocytes** (RBC) and a **lymphocyte** (L). Observe that the lymphocyte is approximately the same size in diameter as the red blood cells and that the **nucleus** (N) occupies most of the cell, leaving a rim of **cytoplasm** (Cy). (Courtesy of Dr. Zulmarie Franco.)

FIGURE 3 Monocyte and erythrocytes. Electron microscopy. ×4,600.

This electron micrograph of circulating blood displays both **erythrocytes** (RBC) and a **monocyte** (M). Observe that the diameter of the monocyte is much greater than that of erythrocytes. Note that the **nucleus** (N) has an indentation and that the cytoplasm has **filopodia** (*arrows*) along its rim. (Courtesy of Dr. Zulmarie Franco.)

FIGURE 4 Eosinophil and erythrocytes. Electron microscopy. ×5,600.

This electron micrograph of circulating blood displays both **erythrocytes** (RBC) and an **eosinophil** (Eo). Observe that the diameter of the eosinophil is much

greater than that of erythrocytes. Note that the bilobed **nu**cleus (N) appears as if it were two separate nuclei and that the cytoplasm has large **specific granules** (*arrows*) whose center is darker than the periphery. (Courtesy of Dr. Zulmarie Franco.)

KEY

Cy	cytoplasm	**L**	lymphocyte	**N**	nucleus
Eo	eosinophil	**M**	monocyte	**RBC**	erythrocyte

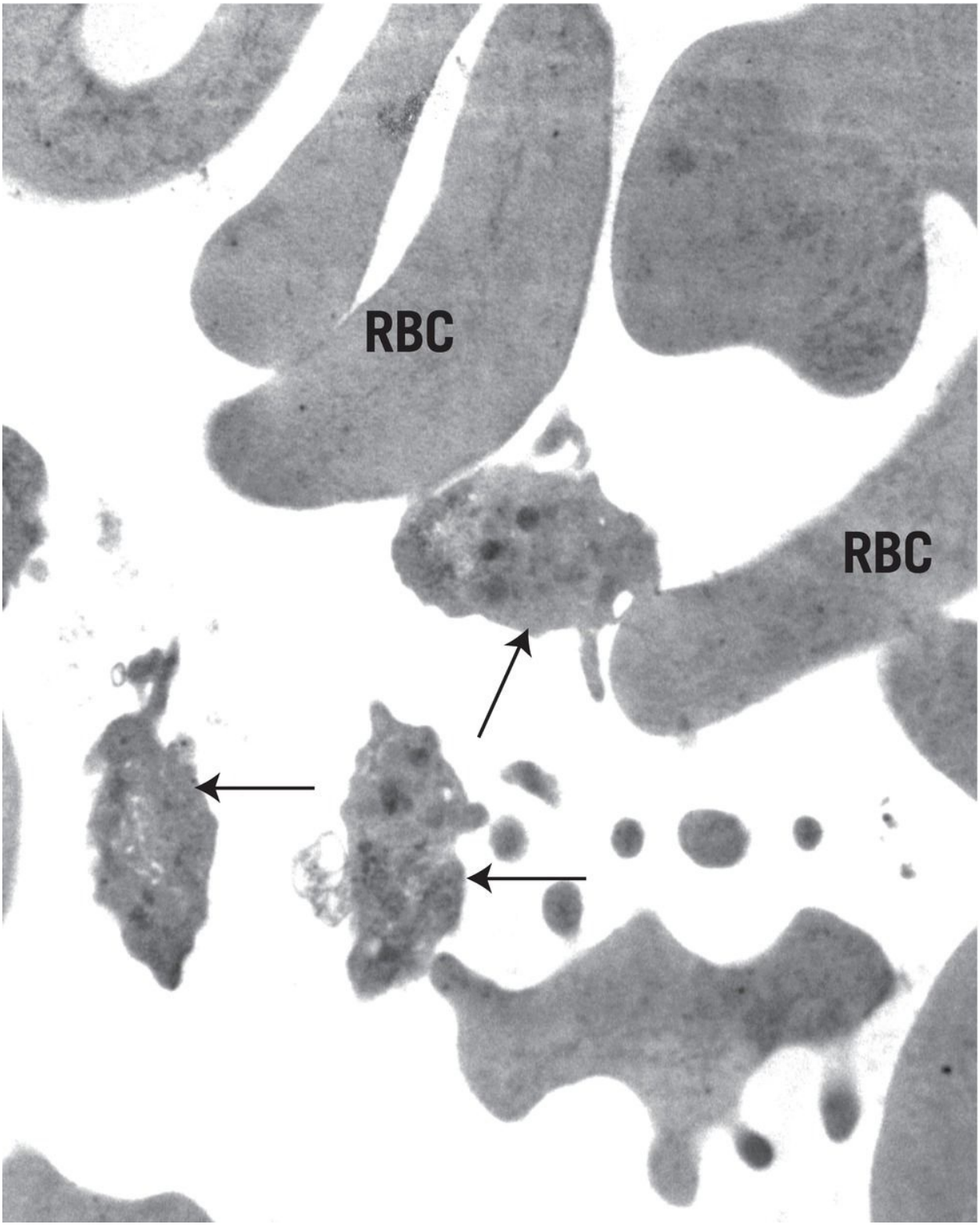

FIGURE 1

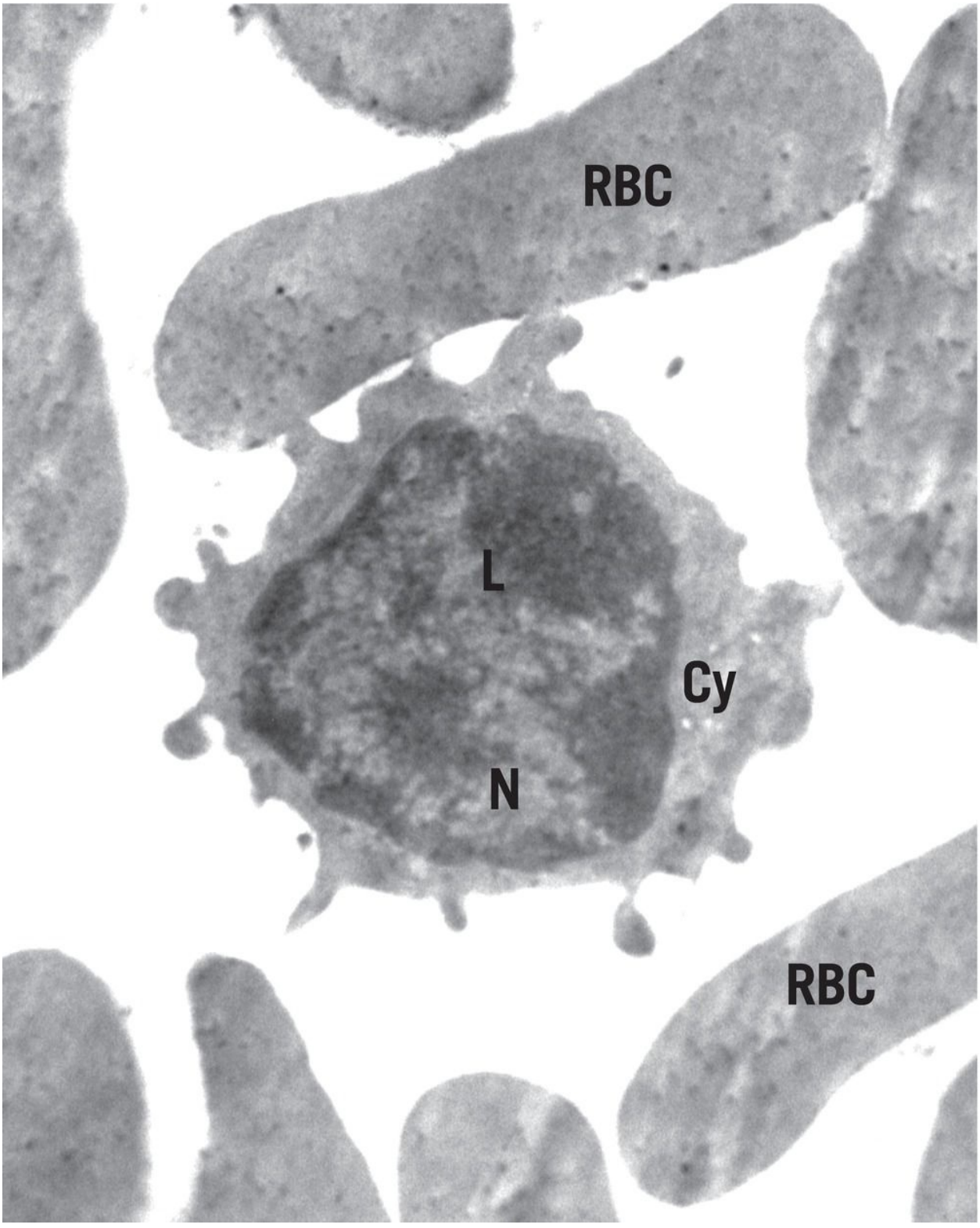

FIGURE 2

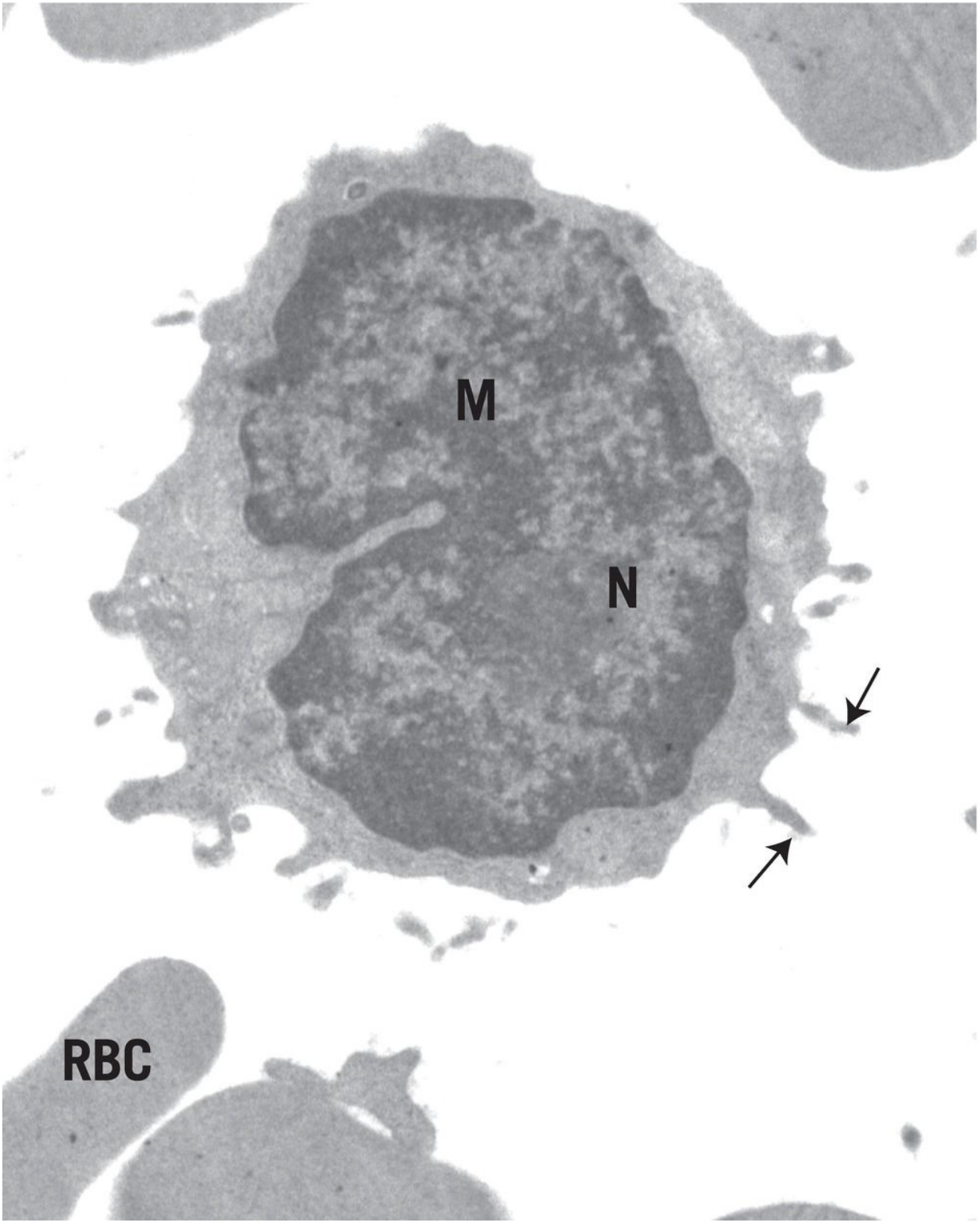

FIGURE 3

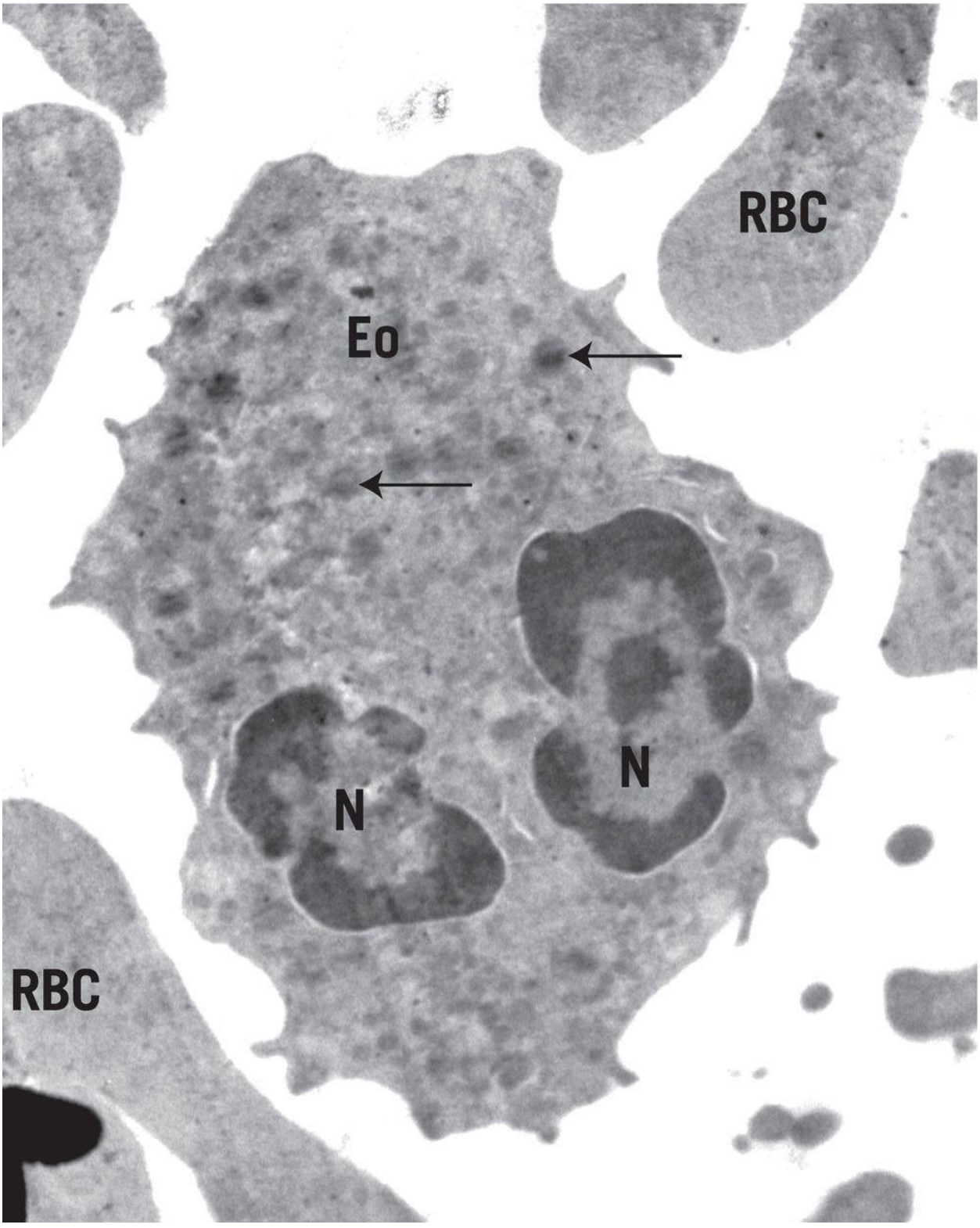

FIGURE 4

Summary of Histologic Organization

I. CIRCULATING BLOOD*

A. Erythrocytes (RBC)

RBCs are pink, biconcave disks that are 7 to 8 μm in diameter. They are filled with hemoglobin and possess no nuclei.

B. Agranulocytes

1. Lymphocytes

Histologically, **lymphocytes** may be **small**, **medium**, or **large** (this bears no relationship to T cells, B cells, or null cells). Most lymphocytes are small (8 to 10 μm in diameter) and possess a dense, blue, acentrically positioned nucleus that occupies most of the cell, leaving a thin rim of light blue, peripheral cytoplasm. Azurophilic granules (lysosomes) may be evident in the cytoplasm.

2. Monocytes

Monocytes are the largest of all circulating blood cells (12 to 15 μm in diameter). There is a considerable amount of **grayish-blue cytoplasm** containing numerous azurophilic granules. The **nucleus** is acentric and kidney-shaped and possesses a coarse chromatin network with clear spaces. Lobes of the nucleus are superimposed on themselves, and their outlines appear to be distinctly demarcated.

C. Granulocytes

1. Neutrophils

Neutrophils are the most populous of the leukocytes, are 9 to 12 μm in diameter and display a light pink cytoplasm housing many azurophilic, tertiary, and smaller specific granules. The specific granules do not stain well, hence the

name of these cells. The nucleus is dark blue, coarse, and multilobed, with most being two-to three-lobed with thin connecting strands.

2. Eosinophils

Eosinophils are 10 to 14 μm in diameter and possess numerous refractive, spherical, large, reddish-orange specific granules. Azurophilic granules are also present. The nucleus, which is brownish-black, is bilobed, resembling sausage links united by a thin connecting strand.

3. Basophils

Basophils, the least numerous of all leukocytes, are 8 to 10 μm in diameter. Frequently, their cytoplasm is so filled with dark, large, basophilic specific granules that they appear to press against the cell membrane, giving it an angular appearance. The specific granules usually mask not only the azurophilic granules, but also the S-shaped, light blue nucleus.

D. Platelets

Platelets, occasionally called **thrombocytes**, are small, round (2 to 4 μm in diameter) cell fragments. As such, they possess no nuclei, are frequently clumped together, and present with a dark blue, central granular region, the **granulomere**, and a light blue, peripheral, clear region, the **hyalomere**.

II. HEMOPOIESIS*

During the maturation process, hemopoietic cells undergo clearly evident morphologic alterations. As the cells become more mature, they decrease in size. Their nuclei also become smaller, the chromatin network appears coarser, and their nucleoli (which resemble pale grayish spaces) disappear. The granulocytes first acquire azurophilic and then specific granules, and their nuclei become segmented. Cells of the erythrocytic series never display granules and eventually lose their nuclei.

A. Erythrocytic Series

1. Proerythroblast

a. Cytoplasm

Light blue to deep blue clumps in a pale grayish-blue background.

b. Nucleus

Round with a fine chromatin network; it is a rich burgundy red with 3 to 5 pale gray nucleoli.

2. Basophilic Erythroblast

a. Cytoplasm

Bluish clumps in a pale blue cytoplasm with a hint of grayish pink in the background.

b. Nucleus

Round, somewhat coarser than the previous stage; burgundy red. A nucleolus or two may be present.

3. Polychromatophilic Erythroblast

a. Cytoplasm

Yellowish pink with bluish tinge.

b. Nucleus

Small and round with a condensed, coarse chromatin network; dark, reddish black. No nucleoli are present.

4. Orthochromatophilic Erythroblast

a. Cytoplasm

Pinkish with a slight tinge of blue.

b. Nucleus

Dark, condensed, round structure that may be in the process of being extruded from the cell.

5. Reticulocyte

a. Cytoplasm

Appears just like a normal, circulating RBC; if stained with supravital dyes (e.g., methylene blue), however, a bluish reticulum—composed mostly of rough endoplasmic reticulum—is evident.

b. Nucleus

Not present.

B. Granulocytic Series

The first two stages of the granulocytic series, the myeloblast and promyelocyte, possess no specific granules. These make their appearance in the myelocyte stage, when the three types of myelocytes (neutrophilic, eosinophilic, and basophilic) may be distinguished from each other. Since they only differ from each other in their specific granules, only the neutrophilic series is described in this summary, with the understanding that myelocytes, metamyelocytes, and stab (band) cells occur in these three varieties.

1. Myeloblast

a. Cytoplasm

Small blue clumps in a light blue background. No granules. Cytoplasmic blebs extend along the periphery of the cell.

b. Nucleus

Reddish-blue, round nucleus with fine chromatin network. Two or three pale gray nucleoli are evident.

2. Promyelocyte

a. Cytoplasm

The cytoplasm is bluish and displays numerous, small, dark, azurophilic granules.

b. Nucleus

Reddish-blue, round nucleus whose chromatin strands appear more coarse than in the previous stage. A nucleolus is usually present.

3. Neutrophilic Myelocyte

a. Cytoplasm

Pale blue cytoplasm containing dark azurophilic and smaller neutrophilic (specific) granules. A clear, paranuclear Golgi region is evident.

b. Nucleus

Round, usually somewhat flattened, acentric nucleus, with a somewhat coarse chromatin network. Nucleoli are not distinct.

4. Neutrophilic Metamyelocyte

a. Cytoplasm

Similar to the previous stage except that the cytoplasm is paler in color and the Golgi area is nestled in the indentation of the nucleus.

b. Nucleus

Kidney-shaped, acentric nucleus with a dense, dark chromatin network. Nucleoli are not present.

5. Neutrophilic Stab (Band) Cell

a. Cytoplasm

A little more blue than the cytoplasm of a mature neutrophil. Both azurophilic and neutrophilic (specific) granules are present.

b. Nucleus

The nucleus is horseshoe-shaped and dark blue, with a very coarse chromatin network. Nucleoli are not present.

---

* All of the colors designated in this summary are based on the Wright or Giemsa's modification of the Romanovsky-type stains as applied to blood smears.

CHAPTER 6

MUSCLE

CHAPTER OUTLINE

GRAPHICS

Graphic 6-1 Molecular Structure of Skeletal Muscle p. 150
Graphic 6-2 Types of Muscle p. 151

TABLES

Table 6-1 Comparison of Skeletal, Smooth, and Cardiac Muscles p. 143
Table 6-2 Characteristics of Skeletal Muscle Fibers p. 144
Table 6-3 Proteins Associated with the Thin Myofilament p. 146
Table 6-4 Proteins Associated with the Thick Myofilament p. 147

PLATES

Plate 6-1 Skeletal Muscle p. 152
Figure 1 Skeletal muscle l.s.
Figure 2 Skeletal muscle x.s.
Figure 3 Skeletal muscle x.s.
Plate 6-2 Skeletal Muscle, Electron Microscopy (EM) p. 154
Figure 1 Skeletal muscle (EM) l.s.
Figure 2 Skeletal muscle (EM) l.s.
Plate 6-3 Myoneural Junction, Light and Electron Microscopy (EM) p. 156
Figure 1 Myoneural junction. Lateral view
Figure 2 Myoneural junction. Surface view
Figure 3 Myoneural junction (EM)
Plate 6-4 Myoneural Junction, Scanning Electron Microscopy (SEM) p. 158
Figure 1 Myoneural junction. Tongue (SEM)
Plate 6-5 Muscle Spindle, Light and Electron Microscopy (EM) p. 159
Figure 1 Muscle spindle
Figure 2 Muscle spindle (EM)
Plate 6-6 Smooth Muscle p. 160
Figure 1 Smooth muscle l.s.
Figure 2 Smooth muscle l.s.
Figure 3 Smooth muscle. Uterine myometrium x.s.
Figure 4a Smooth muscle x.s.
Figure 4b Smooth muscle. Duodenum
Plate 6-7 Smooth Muscle, Electron Microscopy (EM) p. 162
Figure 1 Smooth muscle (EM) l.s.
Plate 6-8 Cardiac Muscle p. 164
Figure 1 Cardiac muscle. Human l.s.
Figure 2 Cardiac muscle. Human l.s.
Figure 3 Cardiac muscle. Human x.s.
Figure 4 Cardiac muscle. Human x.s.
Plate 6-9 Cardiac Muscle, Electron Microscopy (EM) p. 166
Figure 1 Cardiac muscle (EM) l.s.

Review Plate 6-1 p. 168

Figure 1 Skeletal muscle. Human l.s. Paraffin section
Figure 2 Skeletal muscle. Human l.s. Paraffin section
Figure 3 Skeletal muscle. Human x.s. Paraffin section
Figure 4 Skeletal muscle. Human x.s. Paraffin section

Review Plate 6-2 p. 170

Figure 1 Smooth muscle. Human l.s. Paraffin section
Figure 2 Smooth muscle. Human l.s. Paraffin section
Figure 3 Smooth muscle. Human x.s. Paraffin section
Figure 4 Smooth muscle. Human x.s. Paraffin section

Review Plate 6-3 p. 172

Figure 1 Cardiac muscle. Human l.s. Paraffin section
Figure 2 Cardiac muscle. Human l.s. Paraffin section
Figure 3 Cardiac muscle. Human x.s. Paraffin section
Figure 4 Cardiac muscle. Human x.s. Paraffin section

The ability of animals to move is due to the presence of specific cells that have become highly differentiated, so that they function almost exclusively in contraction. The contractile process has been harnessed by the organism to permit various modes of movement and other activities for its survival.

- Some of these activities depend on quick contractions of short duration.
- Others depend on long-lasting contractions without the necessity for rapid

actions.

- Still others depend on powerful, rhythmic contractions that must be repeated in rapid sequences.

These varied needs are accommodated by three types of muscle, namely, skeletal, smooth, and cardiac. There are basic similarities among the three muscle types (Table 6-1).

- They are all **mesodermally derived** and are elongated parallel to their axis of contraction;
- They possess numerous mitochondria to accommodate their high energy requirements.
- All contain **contractile elements** known as **myofilaments**, in the form of **actin** and **myosin**, as well as additional contractile-associated proteins.

Table 6-1 Comparison of Skeletal, Smooth, and Cardiac Muscles

Characteristics	Skeletal Muscle	Smooth Muscle	Cardiac Muscle
Location	Generally attached to skeleton	Generally in hollow viscera, iris, blood vessels	Myocardium, major blood vessels as they enter or leave the heart
Shape	Long, cylindrical parallel fibers	Short, spindle shaped	Branched and blunt ended
Striations	Yes	No	Yes
Number and location of nucleus	Numerous, peripherally	Single, central	One or two, central
T tubules	Present at A–I junctions	No—but caveolae	Present at Z disks
Sarcoplasmic reticulum	Complex surrounds myofilaments forming meshwork. Forms triads with T tubules	Some smooth sarcoplasmic reticulum but poorly developed	Less developed than in skeletal muscle; forms diads with T tubules
Gap junctions	No	Yes	Yes—within intercalated disks
Control of contraction	Voluntary	Involuntary	Involuntary
Sarcomere	Yes	No	Yes
Regeneration	Restrictive	Extensive	Perhaps some limited
Histological distinction	Multiple striations and numerous peripherally located nuclei	No striations, central nucleus	Intercalated disks

Myofilaments of skeletal and cardiac muscles are arranged in a specific ordered array that gives rise to a repeated sequence of uniform banding along their length—hence their collective name, **striated muscle**.

Since muscle cells are much longer than they are wide, they are commonly referred to as **muscle fibers**. However, it must be appreciated that these fibers are living entities, unlike the nonliving fibers of connective tissue. Neither are they analogous to nerve fibers, which are living extensions of nerve cells.

Often, certain unique terms are used to describe muscle cells:

- muscle cell membrane is **sarcolemma** (although earlier use of this term included the attendant external lamina and reticular fibers),
- cytoplasm is **sarcoplasm**,
- mitochondria are **sarcosomes**, and
- endoplasmic reticulum is **sarcoplasmic reticulum**.

Skeletal Muscle

Skeletal muscle (see Graphics 6-1 and 6-2) is invested by a dense collagenous connective tissue known as the

- **epimysium**, which penetrates the substance of the gross muscle, separating

it into fascicles.

- Each fascicle is surrounded by **perimysium**, a looser connective tissue.
- Finally, each individual muscle fiber within a fascicle is enveloped by fine reticular fibers, the **endomysium**.

The vascular and nerve supply of the muscle travel in these interrelated connective tissue compartments.

There are three types of skeletal muscle fibers: **red**, **white**, and **intermediate,** depending on their contraction velocities, mitochondrial content, and types of enzymes the cell contains (see Table 6-2).

Table 6-2 Characteristics of Skeletal Muscle Fibers

Muscle Type	Myoglobin Content	Mitochondrial Population	Enzyme Content	APT Generation	Contraction Characteristics
Red (slow)	High	Abundant	High in oxidative enzymes, low ATPase	Oxidative phosphorylation	Slow and repetitive; not easily fatigued
Intermediate	Intermediate	Intermediate	Intermediate-oxidative enzymes and ATPase	Oxidative phosphorylation and anaerobic glycolysis	Fast but not easily fatigued
White (fast)	Low	Sparse	Low oxidative enzymes; high ATPase and phosphorylases	Anaerobic glycolysis	Fast and easily fatigued

Each gross muscle, for example, the biceps, usually possesses all three types of muscle cells. The innervation of a particular muscle cell determines whether it is red, white, or intermediate. Each skeletal muscle fiber is roughly cylindrical in shape, possessing numerous elongated nuclei located at the periphery of the cell, just deep to the sarcolemma.

Longitudinally sectioned muscle fibers display intracellular cylindrical contractile elements, which are the parallel arrays of longitudinally disposed **myofibrils**.

- This arrangement of myofibrils produces an overall effect of **cross-banding** of alternating light and dark bands traversing each skeletal muscle cell. The dark bands are **A bands**, and the light bands are **I bands**.
- Each I band is bisected by a thin dark **Z disc**, and the region of the myofibril extending from Z disc to Z disc, the **sarcomere**, is the contractile unit of skeletal muscle cell.
- The A band is bisected by a paler **H zone**, the center of which is marked by the dark **M disc**.

When skeletal muscle contracts, the bands display characteristic configurations, in that the width of the A band remains constant, the two Z discs move closer to each other approaching the A band, the I band becomes much narrower, and the M line and H zone are no longer evident.

Each Z disc is surrounded by intermediate filaments, known as **desmin**. The desmin filaments are bound to each other and to the Z discs by **plectin** filaments, and the heat shock protein, **αβ-crystallin**, which protects the proximal aspect of the desmin intermediate filaments from damage by binding to them at their contact with the Z disc.

- The distal ends of the desmin filaments insert into **costameres**, regions of the cytoplasmic aspect of the muscle cell membrane that are well endowed with integral and associated proteins known as the **dystrophin-associated glycoprotein complex**.
- The **desmin-plectin-αβ-crystallin complex**, along with the costameres, ensure that the myofibrils of a muscle cell are aligned in the appropriate fashion so that the contraction of all of the myofibrils of each muscle cell occurs in a synchronized fashion. Desmin filaments have also been noted to attach Z discs to other components of the cell, such as mitochondria, nucleus, and constituents of the skeletal muscle cytoskeleton.

Cardiac Muscle

Cardiac muscle (see Graphic 6-2) cells are also striated, but each cell usually contains only one centrally placed nucleus. These cells form specialized junctions known as **intercalated discs**, as they interdigitate with each other.

- These intercalated discs act as Z discs as well as regions of intercellular adhering and communication junctions.
- Z discs have **transverse portions** that specialize in cell–cell attachments by forming numerous desmosomes and fasciae adherentes and **lateral portions** that are rich in gap junctions, thus permitting cell-to-cell communications to occur.

Heart muscle contraction is involuntary, and the cells possess an inherent rhythm.

- The heart possesses a group of specialized cardiac muscle cells known as the **SA node** (sinoatrial node), which establishes the rate of contraction and initiates contraction of the atrial muscles.

- The impulse is transmitted to another group of specialized cardiac muscle cells, the **AV node** (atrioventricular node), which holds up the impulse for a few milliseconds; the impulse then travels along the **bundle of His** to the **Purkinje fibers** (both of which are specialized cardiac muscle cells) to cause contraction of the ventricles.
- The SA node receives input from the sympathetic and parasympathetic components of the autonomic nervous system; the former increases and the latter decreases the rate of contraction of the heart.

Smooth Muscle

Smooth muscle (see Graphic 6-2) is also involuntary. Each fusiform smooth muscle cell houses a single, centrally placed nucleus, which becomes corkscrew shaped during contraction of the cell. Smooth muscle cells contain an apparently haphazard arrangement of thick and thin filaments, whose interdigitation during contraction is harnessed by an intermediate type of filament. These intermediate filaments, **desmin** and **vimentin**, form dense bodies where they cross each other and at points of attachment to the cytoplasmic aspect of the sarcolemma. It is interesting to note that although the thin filaments of smooth muscle possess **F actin** and **tropomyosin**, troponin is absent, and its function is assumed by **calmodulin**, which becomes complexed with calcium. Smooth muscle may be of the **multiunit type**, in which each cell possesses its own nerve supply, or of the **unitary** (visceral) smooth muscle type, in which nerve impulses are transmitted via **nexus** (**gap junctions**) from one muscle cell to its neighbor.

Histophysiology

I. MYOFILAMENTS

Electron microscopy has revealed that banding is the result of interdigitation of thick and thin myofilaments. The I band consists solely of thin filaments, whereas the A band, with the exception of its H and M components, consists of both thick and thin filaments. During contraction, the thick and thin filaments slide past each other (see **Section II**), and the Z discs are brought near the ends

of the thick filaments.

A. Thin Filaments

Thin filaments (7 nm in diameter and 1 μm in length) are composed of **F actin**, double-helical polymers of **G actin** molecules, resembling a pearl necklace twisted upon itself (Table 6-3). Each groove of the helix houses linear **tropomyosin** molecules (each 40 nm in length) positioned end to end. Associated with each tropomyosin molecule is a **troponin** molecule composed of three polypeptides—**troponin T (TnT)**, **troponin I (TnI)**, and **troponin C (TnC)**. TnI binds to actin, masking its active site (where it is able to interact with myosin II); TnT binds to tropomyosin; and TnC (a molecule similar to **calmodulin**) has a high affinity for calcium ions. The **plus end** of each thin filament is bound to a Z disc by **α-actinin** and is capped by a molecule known as **cap Z,** which prevents the addition or deletion of G actin molecules to or from the plus end. Two **nebulins**, inelastic proteins that ensure that the thin filament is of the proper length, entwine along the entire extent of each thin filament and anchor it to the Z disc. The **negative end** of each thin filament extends to the junction of the A and I bands and is capped by **tropomodulin,** which prevents the addition or deletion of G actin molecules to or from the minus end. Thus, the length of the thin filament is precisely controlled by the two nebulins and the two cap proteins.

Table 6-3 Proteins Associated with the Thin Myofilament

Protein	Function
G actin	Monomers assemble to form the F actin component of the thin myofilament; interacts with myosin II during skeletal muscle contraction
Tropomyosin	Linear molecules that assemble head to tail and occupy the grooves in the F actin
Troponin	Complex of three molecules (TnC, TnT, and TnI) that is associated with each tropomyosin molecule
TnC	Binds calcium ions
TnT	Binds the troponin complex to tropomyosin
TnI	Binds to actin, masking its active site, thus inhibiting myosin II–actin interaction
Cap Z	That portion of the Z disc that forms a cap on the plus end of the F actin preventing it from adding or deleting G actins from the thin myofilament
α-Actinin	Fastens the thin myofilament's plus end to the Z disc
Nebulin	Inelastic protein that, along with its counterpart, anchors each thin myofilament to the Z disc, stabilizing its length and position in the sarcomere
Tropomodulin	Forms a cap on the minus end of the F actin preventing it from adding or deleting G actins from the thin myofilament

TnC, troponin C; TnI, troponin I; TnT, troponin T.

B. Thick Filaments

Thick filaments (15 nm in diameter and 1.5 μm in length) are composed of 200 to 300 **myosin II molecules** arranged in an antiparallel fashion (Table 6-4). Each myosin molecule is composed of two pairs of light chains and two identical heavy chains. Each **myosin heavy chain** resembles a golf club, with a linear tail and a globular head, where the tails are wrapped around each other in a helical fashion. The enzyme **trypsin** cleaves each heavy chain into a linear (most of the tail) segment **(light meromyosin)** and a globular segment with the remainder of the tail (**heavy meromyosin**). Another enzyme, papain, cleaves **heavy meromyosin** into a short tail region (**S2 fragment**) and a pair of globular regions (**S1 fragments**). A pair of **myosin light chains** is associated with each S1 fragment. S1 fragments have **ATPase activity** but require the association with actin for this activity to be manifest. Thick filaments are anchored to Z discs by the linear, elastic protein **titin** and are linked to adjacent thick filaments, at the M line, by the proteins **myomesin** and **C protein**. Since titin molecules form an elastic lattice around the thick filaments, they facilitate the maintenance of the spatial relationship of these thick filaments to each other, as well as to the thin filaments. It should be noted that each thick filament is tethered to opposite Z discs of each sarcomere by four titin molecules.

Table 6-4 Proteins Associated with the Thick Myofilament

Protein	Function
Myosin II	Principal protein of the thick myofilament; it is composed of two heavy chains and four light chains; interacts with the actin of the thin myofilament to achieve shortening of the sarcomere
Titin	Elastic protein that fastens the thick filament to the Z disc thereby fixing its place in the sarcomere
Myomesin	Protein that cross-links adjacent myosin II molecules to each other at the M line
C protein	Assists myomesin in cross-linking adjacent myosin II molecules to each other at the M line

II. SLIDING FILAMENT MODEL OF SKELETAL MUSCLE CONTRACTION

Nerve impulses, transmitted at the **myoneural junction** across the **synaptic cleft** by **acetylcholine**, cause a wave of depolarization of the sarcolemma, with the eventual result of muscle contraction. This wave of depolarization is distributed throughout the muscle fiber by transverse tubules (T tubules), tubular invaginations of the sarcolemma. The **T tubules** become closely associated with the terminal cisterns of the sarcoplasmic reticulum (SR), so that each T tubule is

flanked by two of these elements of the SR, forming a triad. **Voltage-sensitive** integral proteins, **dihydropyridine-sensitive receptors (DHSR)**, located in the T tubule membrane, are in contact with **calcium channels** (**ryanodine receptors**) in the terminal cisternae of the **sarcoplasmic reticulum (SR)**. This complex is visible with the electron microscope and is referred to as **junctional feet**.

During depolarization of the skeletal muscle sarcolemma, the DHSRs of the T tubule undergo voltage-induced conformational change, causing the calcium channels of the terminal cisternae to open, permitting the influx of Ca^{2+} ions into the cytosol. **Troponin C** of the thin filament **binds the calcium ions** and by changing its conformation presses the **tropomyosin** deeper into the grooves of the F actin filament, thus exposing the **active site** (myosin-binding site) on the **actin** molecule. **ATP**, bound to the globular head **(S1 fragment)** of the myosin II molecule, is **hydrolyzed**, but both **ADP** and **P_i remain attached** on the S1. The myosin II molecule swivels so that the myosin head approximates the active site on the actin molecule. The P_i moiety is released, and in the presence of **calcium**, a link is formed between the **actin** and **myosin**. The bound **ADP** is freed, and the **myosin head** alters its conformation, **moving the thin filament** toward the center of the sarcomere. A new **ATP** attaches to the globular head, and the **myosin dissociates** from the active site of the **actin**. This cycle is repeated 200 to 300 times for complete contraction of the sarcomere.

Relaxation ensues when the **calcium pump** of the **SR** transports calcium from the cytosol into the SR cisterna, where it is bound by **calsequestrin.** The decreased cytosolic Ca^{2+} induces TnC to lose its bound calcium ions, the TnC molecule returns to its previous conformational state, the tropomyosin molecule returns to its original location, and the active site of the actin molecule is once again masked.

II. SMOOTH MUSCLE

A. Contractile Elements

- Although the **thick** and **thin myofilaments** of smooth muscle are not arranged into myofibrils, they are organized so that they are aligned obliquely to the longitudinal axis of the cell.
- **Myosin II molecules** of smooth muscle are unusual, since the **light meromyosin moiety** is folded in such a fashion that its free terminus binds

to a “sticky region” of the globular S1 portion.

- The thin filaments, composed of actin, possess tropomyosin as well as two additional proteins:
  - **caldesmon**, which masks the active site of the actin monomers and
  - **calponin**, whose function resembles that of troponin of skeletal muscle, in that it obstructs the ATPase activity of myosin II.
- The thin filaments are attached to cytoplasmic densities as well as to dense bodies along the cytoplasmic aspect of the sarcolemma, Z disc analogs (containing α-actinin and Z disc proteins), as are the intermediate filaments (desmin in multiunit smooth muscle and both vimentin and desmin in unitary smooth muscle cells). The cytosol is rich in calmodulin and the enzyme myosin light-chain kinase, whereas troponin is absent.

B. Contraction

For smooth muscle contraction to occur, calcium ions, released from **caveolae**, permit the phosphorylation of calponin, and the phosphorylated calponin cannot inhibit contraction from occurring. Calcium ions also bind to calmodulin, and the **Ca^{2+}-calmodulin complex** binds to caldesmon, causing it to unmask the active site of actin and activates **myosin light-chain kinase**, which **phosphorylates** one of the **myosin II light chains**, altering its conformation. The phosphorylation causes the free terminus of the light meromyosin to be released from the S1 moiety. **ATP** binds to the **S1**, and the resultant interaction between actin and myosin is similar to that of skeletal (and cardiac) muscle. As long as calcium and ATP are present, the smooth muscle cell will remain contracted. Smooth muscle contraction lasts longer but develops slower than cardiac or skeletal muscle contraction. It should be noted that unlike in skeletal muscle where the myosin II molecules are assembled in an antiparallel fashion, and the center of the thick filament has only light meromyosin in its middle, in smooth muscle the heavy meromyosin heads are present even along the middle of the thick filament. Because of this arrangement of the myosin II molecules in the thick filament, contraction lasts longer than in skeletal muscle.

CLINICAL CONSIDERATIONS

Myasthenia Gravis

Myasthenia gravis is an autoimmune disease that is characterized by incremental weakening of skeletal muscles. Antibodies formed against acetylcholine receptors of skeletal muscle fibers bond to and, thus, block these receptors. The number of sites available for the initiation of depolarization of the muscle sarcolemma is decreased. The gradual weakening affects the most active muscles first (muscles of the face, eyes, and tongue), but eventually the muscles of respiration become compromised and the individual dies of respiratory insufficiency.

Duchenne's Muscular Dystrophy

Duchenne's muscular dystrophy is a muscle degenerative disease that is due to an X-linked genetic defect that strikes 1 in 30,000 males. The defect results in the absence of dystrophin molecules in the muscle cell membrane. Dystrophin is a protein that functions in the interconnection of the cytoskeleton to transmembrane proteins that interact with the extracellular matrix as well as in providing structural support for the muscle plasmalemma. Individuals afflicted with Duchenne's muscular dystrophy experience muscle weakness by the time they are 7 years of age and are usually wheelchair bound by the time they are 12 years old. It is very unusual to have these patients survive into their early 20s.

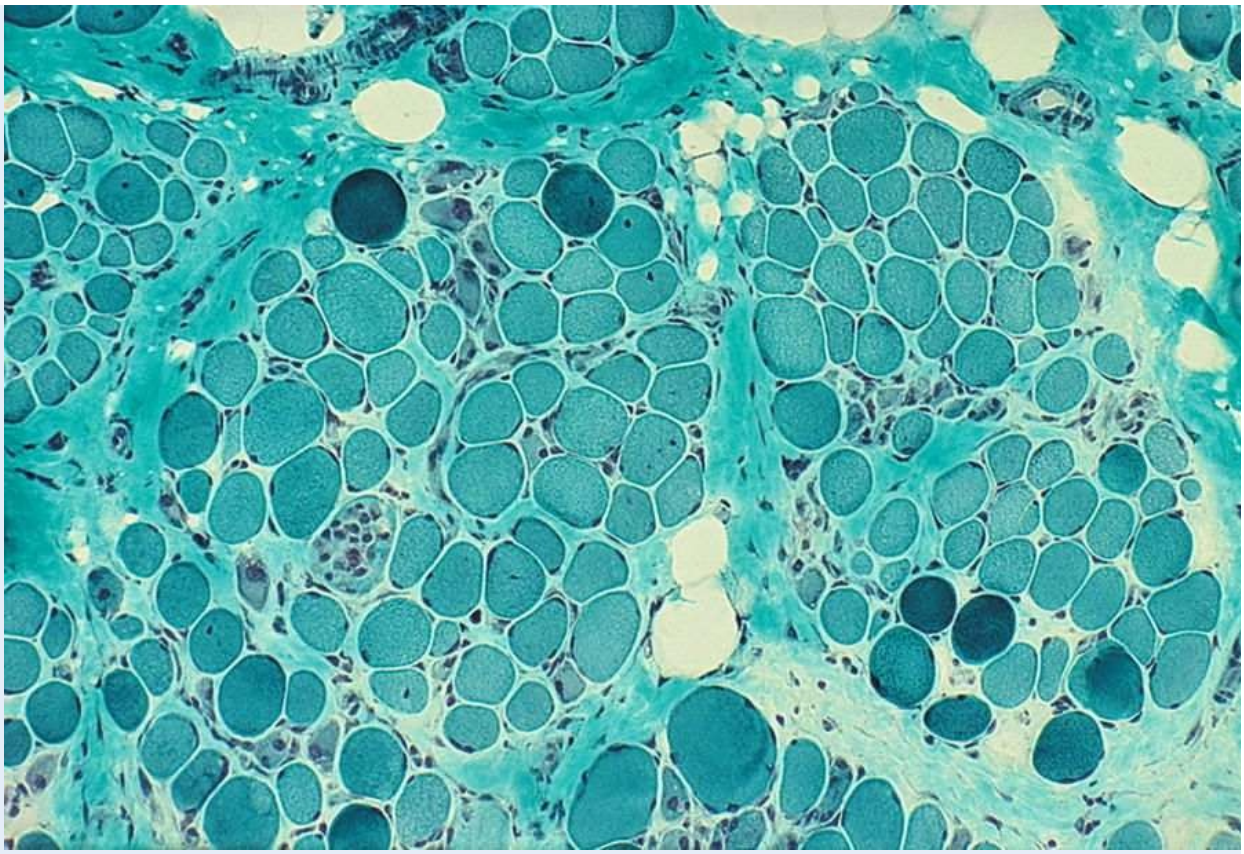

This photomicrograph of a biopsy from the vastus lateralis muscle of a patient suffering from Duchenne's muscular dystrophy was stained by a modified Gomori trichrome stain. Note the numerous necrotic muscle cells and the presence of fibrosis evidenced by the thickened endomysium and perimysium. (Reprinted from Rubin E, Strayer DS, et al., eds. Rubin's Pathology. Clinicopathologic Foundations of Medicine, 7th ed. Baltimore: Lippincott Williams & Wilkins, 2014. p. 1387, with permission.)

Muscle Cramps

A sudden, powerful contraction of a muscle or muscle group is a painful event known as a muscle cramp. It may occur in people of all ages and is usually due to lowered blood flow to the muscle(s), lowered levels of potassium, or vigorous exercise without proper warm-up (stretching). Cramps can also occur at night, and they usually involve the muscles of the lower leg.

Pompe's Disease

Pompe's disease is one of the inherited metabolic glycoge-storage diseases where the cells of the patient are unable to degrade glycogen due to an **acid maltase deficiency**. The inability to degrade glycogen results in the

accumulation of glycogen in the lysosomes. There are two types of this disease, the early onset that occurs in the infant and the late onset that occurs either in childhood or in the adult. The early onset is fatal, and children do not usually live past 2 years of age; the symptoms are enlargement of the heart and liver, generalized weakness, and lack of muscle tone. Death results from cardiac and respiratory failure. The late-onset form differs from the juvenile condition in that the cardiac complications are not as assiduous but muscle weakness, especially of the legs, is more pronounced. Recent advancement in the treatment of Pompe's disease appears to decrease the mortality rate as well as the severity of the condition.

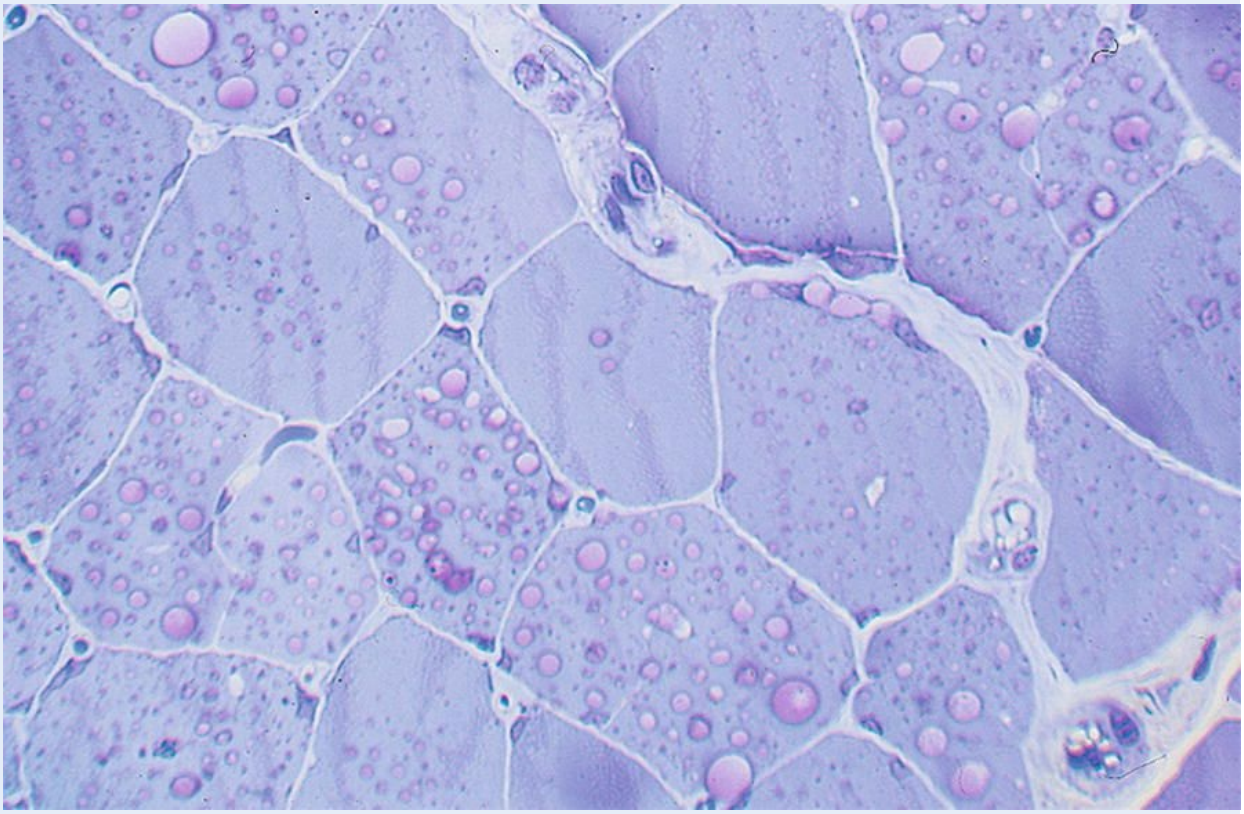

This cross section of skeletal muscle cells from a patient with adult-onset Pompe's disease, stained with toluidine blue, displays enlarged lysosomes filled with pinkish-colored glycogen. (Reprinted from Rubin R, Strayer D, et al., eds. Rubin's Pathology. Clinicopathologic Foundations of Medicine, 5th ed. Baltimore, MD: Lippincott Williams & Wilkins, 2008. p. 1164, with permission.)

GRAPHIC 6-1 Molecular Structure of Skeletal Muscle

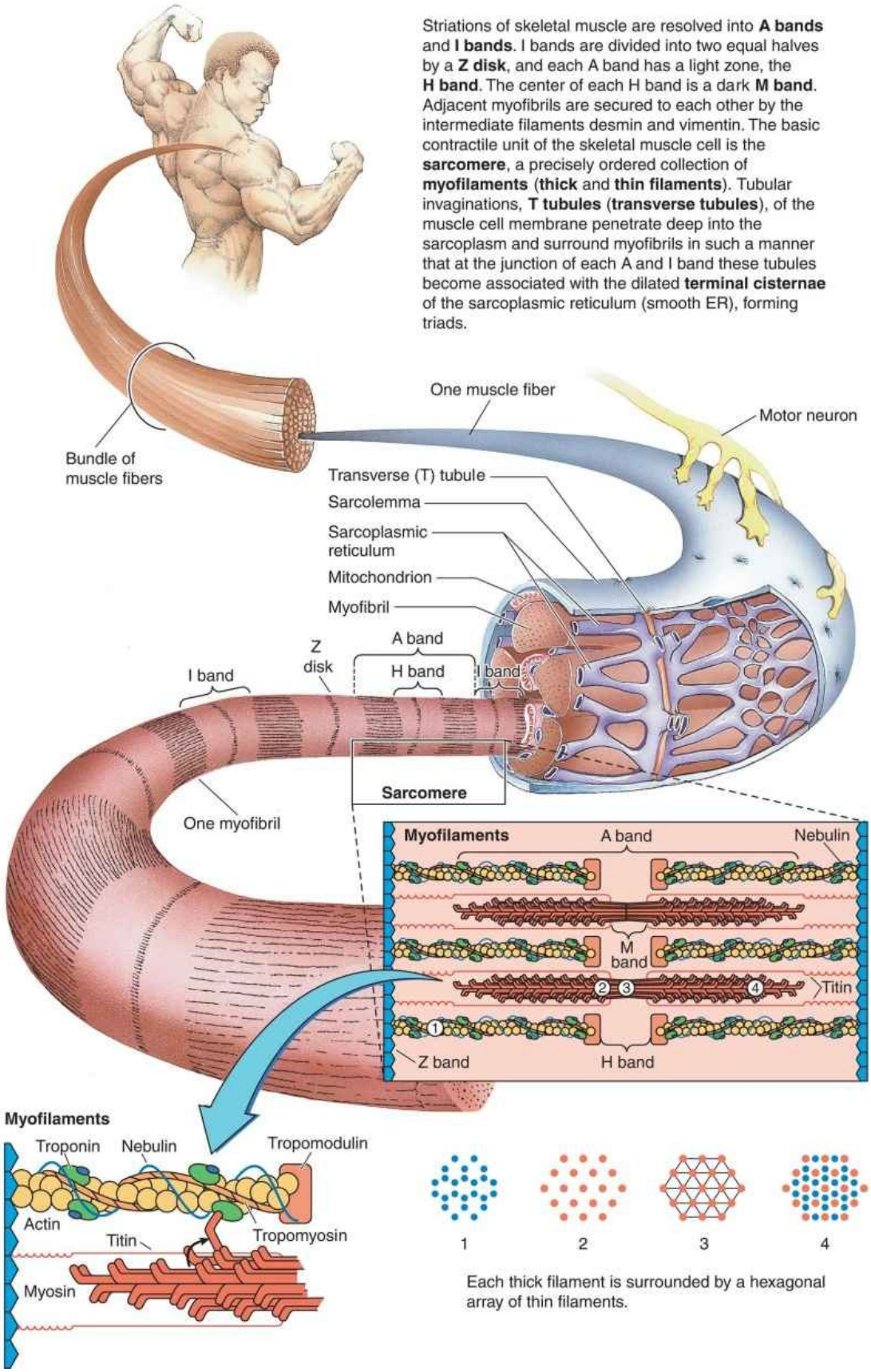
Striations of skeletal muscle are resolved into **A bands** and **I bands**. I bands are divided into two equal halves by a **Z disk**, and each A band has a light zone, the **H band**. The center of each H band is a dark **M band**. Adjacent myofibrils are secured to each other by the intermediate filaments desmin and vimentin. The basic contractile unit of the skeletal muscle cell is the **sarcomere**, a precisely ordered collection of **myofilaments** (**thick** and **thin filaments**). Tubular invaginations, **T tubules** (**transverse tubules**), of the muscle cell membrane penetrate deep into the sarcoplasm and surround myofibrils in such a manner that at the junction of each A and I band these tubules become associated with the dilated **terminal cisternae** of the sarcoplasmic reticulum (smooth ER), forming triads.
Bundle of muscle fibers
One muscle fiber
Motor neuron
Transverse (T) tubule
Sarcolemma
Sarcoplasmic reticulum
Mitochondrion
Myofibril
Z disk
A band
H band
I band
I band
Sarcomere
One myofibril
Myofilaments
A band
Nebulin
M band
Titin
Z band
H band
Myofilaments
Troponin
Nebulin
Tropomodulin
Actin
Titin
Tropomyosin
Myosin
1
2
3
4
Each thick filament is surrounded by a hexagonal array of thin filaments.

GRAPHIC 6-2 Types of Muscle

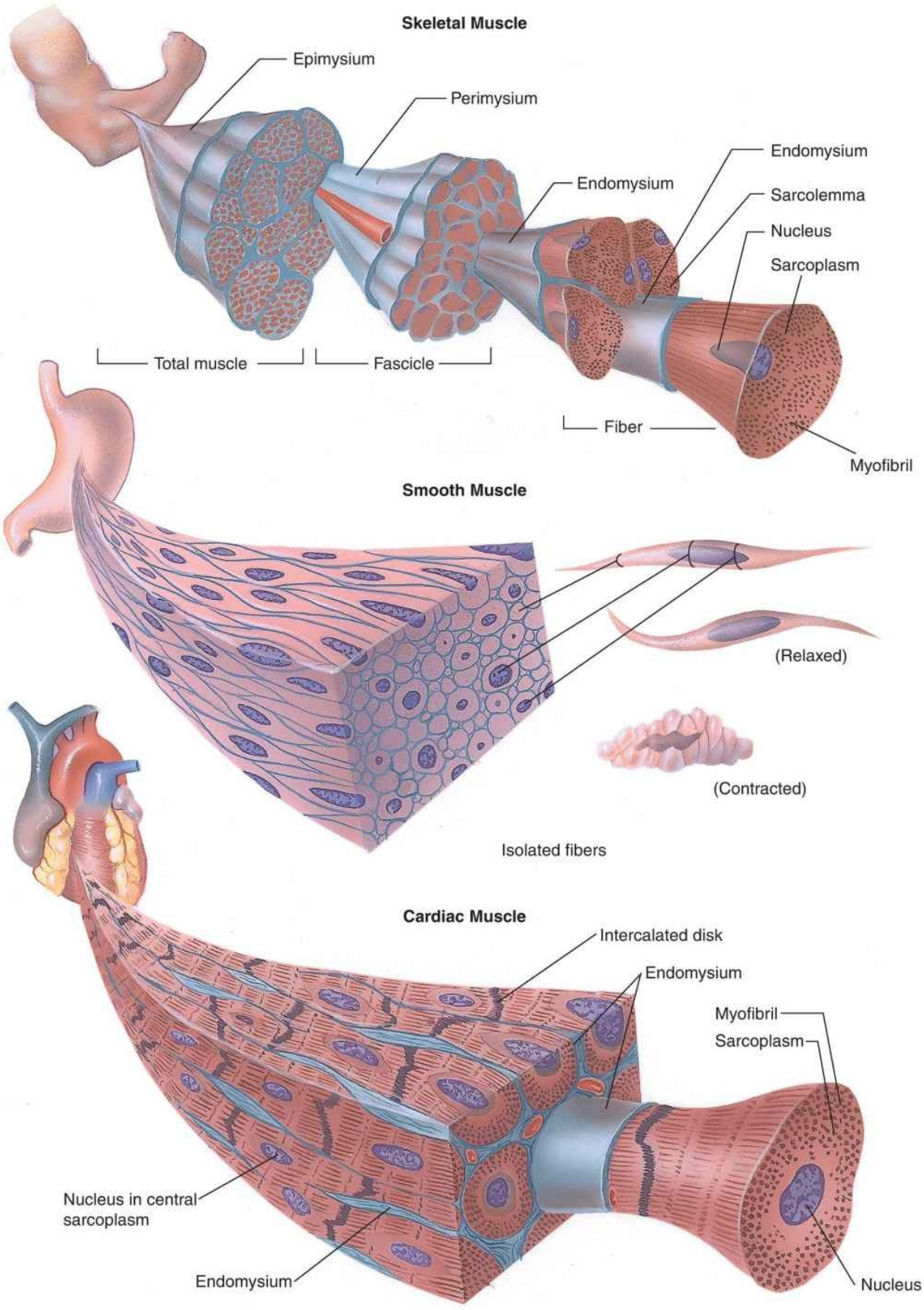
Skeletal Muscle
Epimysium
Perimysium
Endomysium
Endomysium
Sarcolemma
Nucleus
Sarcoplasm
Total muscle
Fascicle
Fiber
Myofibril
Smooth Muscle
(Relaxed)
(Contracted)
Isolated fibers
Cardiac Muscle
Intercalated disk
Endomysium
Myofibril
Sarcoplasm
Nucleus in central sarcoplasm
Endomysium
Nucleus

PLATE 6-1 Skeletal Muscle

FIGURE 1 Skeletal muscle. l.s. Monkey. Plastic section. ×800.

This photomicrograph displays several of the characteristics of skeletal muscle in longitudinal section. The muscle fibers are extremely long and possess a uniform diameter. Their numerous **nuclei** (N) are peripherally located. The intercellular space is occupied by endomysium, with its occasional flattened **connective tissue cells** (CT) and reticular fibers. Two types of striations are evident: longitudinal and transverse. The longitudinal striations represent **myofibrils** (M) that are arranged in almost precise register with each other. This ordered arrangement is responsible for the dark and light transverse banding that gives this type of muscle its name. Note that the **light band** (I) is bisected by a narrow, dark line, the **Z disc** (Z). The **dark band** (A) is also bisected by the clear **H zone** (H). The center of the H zone is occupied by the M disc, appearing as a faintly discernible dark line in a few regions. The basic contractile unit of skeletal muscle is the **sarcomere** (S), extending from one Z disc to its neighboring Z disc. During muscle contraction, the myofilaments of each sarcomere slide past one another, pulling Z discs closer to each other, thus shortening the length of each sarcomere. During this movement, the width of the A band remains constant, whereas the I band and H zone disappear.

FIGURE 2 Skeletal muscle. x.s. Monkey. Paraffin section. ×132.

Portions of a few fascicles are presented in this photomicrograph. Each fascicle is composed of numerous **muscle fibers** (F) that are surrounded by connective tissue elements known as the **perimysium** (P), which houses nerves and blood vessels supplying the fascicles. The nuclei of endothelial, Schwann, and connective tissue cells are evident as black dots in the perimysium. The peripherally placed **nuclei** (N) of the skeletal muscle fibers appear as black dots; however, they are all within the muscle cell. Nuclei of satellite cells are also present, just external to the muscle fibers, but their identification at low magnification is questionable. The *boxed area* is presented at a higher magnification in Figure 3.

FIGURE 3 Skeletal muscle. x.s. Monkey. Paraffin section. ×540.

This is a higher magnification of the *boxed area* of Figure 2. Transverse sections of several muscle fibers demonstrate that these cells appear to be polyhedral, that they possess peripherally placed **nuclei** (N), and that their **endomysia** (E) house numerous **capillaries** (C). Many of the capillaries are difficult to see because they are collapsed in a resting muscle. The pale sarcoplasm occasionally appears granular, due to the transversely sectioned **myofibrils** (M). Occasionally, nuclei that appear to belong to **satellite cells** (SC) may be observed, but definite identification cannot be expected. Moreover, the well-defined outline of each fiber was believed to be due to the sarcolemma, but now, it is known to be due more to the adherent basal lamina and endomysium.

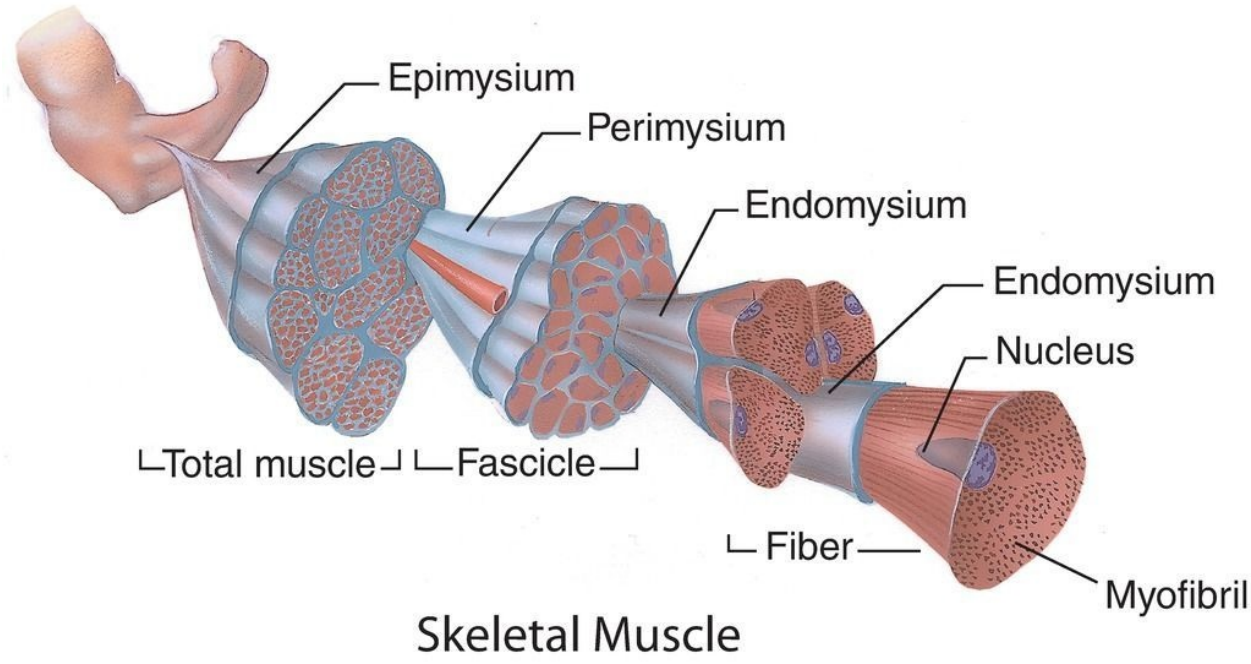

Skeletal Muscle

KEY					
A	A band	**H**	H zone	**S**	sarcomere
C	capillary	**I**	I band	**SC**	satellite cell
CT	connective tissue	**M**	myofibrils	**Z**	Z disc
E	endomysium	**N**	nucleus		
F	muscle fiber	**P**	perimysium		

FIGURE 1

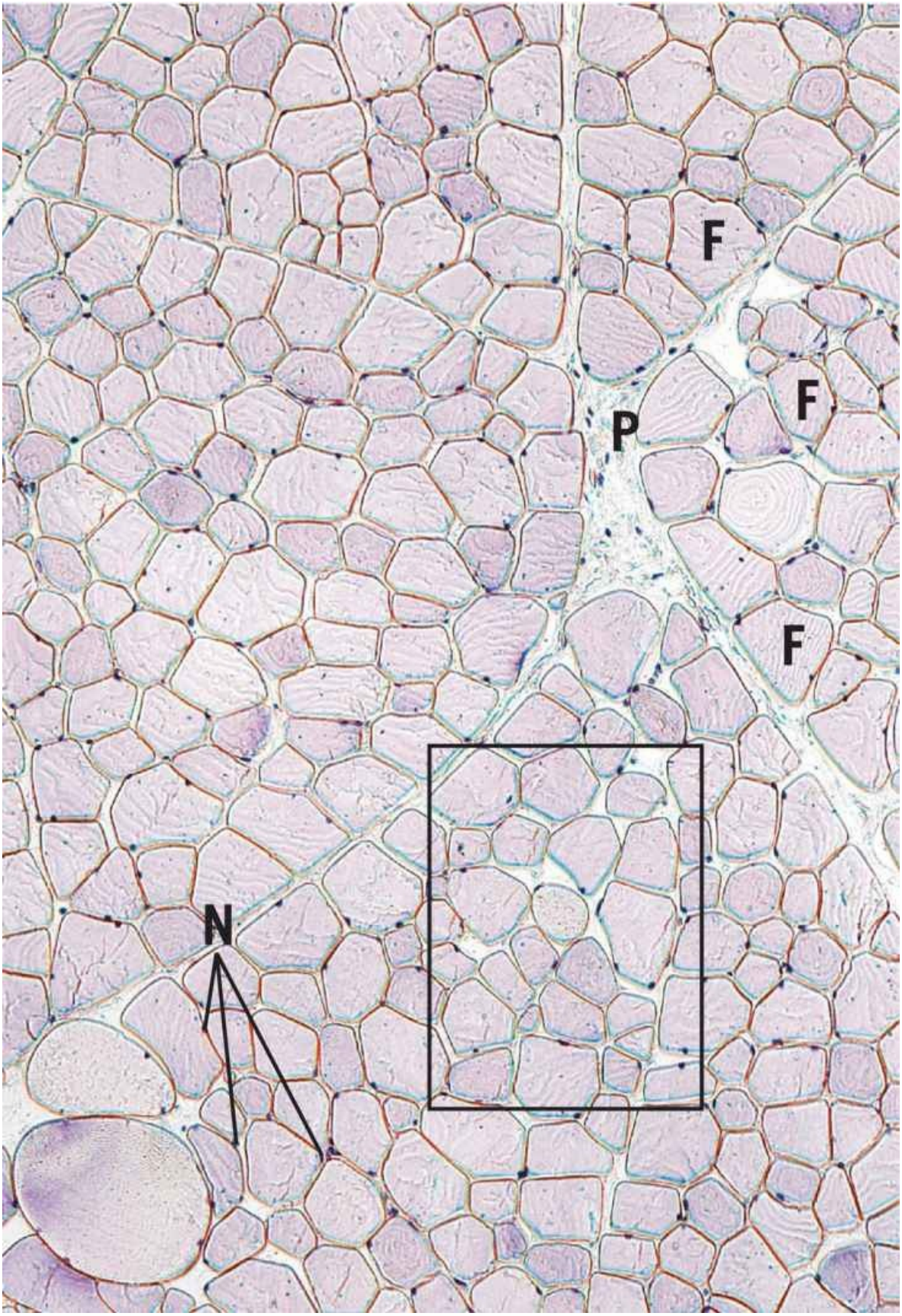
F
F
P
F
N

FIGURE 2

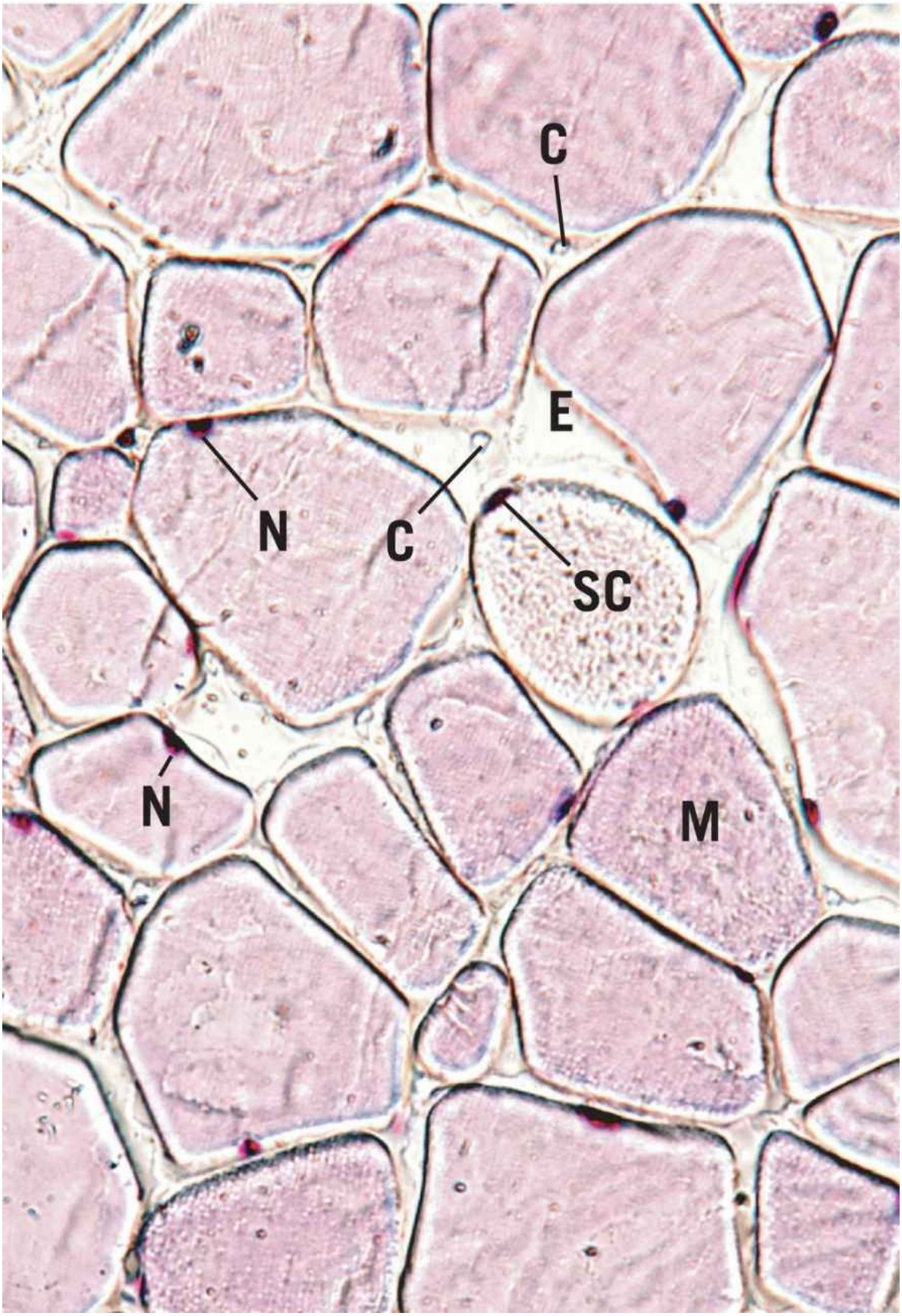
C
E
N
C
SC
N
M

FIGURE 3

PLATE 6-2 Skeletal Muscle, Electron Microscopy

FIGURE 1 Skeletal muscle. l.s. Rat. Electron microscopy. ×17,100.

This moderately low-power electron micrograph of skeletal muscle was sectioned longitudinally. Perpendicular to its longitudinal axis, note the dark and light cross-bandings. The **A band** (A) in this view extends from the upper left-hand corner to the lower right-hand corner and is bordered by an **I band** (I) on either side. Each I band is traversed by a **Z disc** (Z). Observe that the Z disc has the appearance of a dashed line, since individual myofibrils are separated from each other by sarcoplasm. Note that the extent of a **sarcomere** (S) is from Z disc to Z disc and that an almost precise alignment of individual myofibrils ensures the specific orientation of the various bands within the sarcomere. The **H zone** (H) and the **M disc** (MD) are clearly defined in this electron micrograph. Mitochondria are preferentially located in mammalian skeletal muscle, occupying the region at the level of the I band as they wrap around the periphery of the myofibril. Several sarcomeres are presented at a higher magnification in Figure 2. (Courtesy of Dr. J. Strum.)

FIGURE 2 Skeletal muscle. l.s. Rat. Electron microscopy. ×28,800.

This is a higher-power electron micrograph presenting several sarcomeres. Note that the **Z discs** (Z) possess projections (*arrows*) to which the **thin myofilaments** (tM) are attached. The **I band** (I) is composed only of thin filaments. **Thick myofilaments** (TM) interdigitate with the thin filaments from either end of the sarcomere, resulting in the **A band** (A). However, the thin filaments in a relaxed muscle do not extend all the way to the center of the A band; therefore, the **H zone** (H) is composed only of thick filaments. The center of each thick filament appears to be attached to its neighboring thick filament, resulting in localized thickenings, collectively comprising the **M disc** (MD).

During muscle contraction, the thick and thin filaments slide past each other, thus pulling the Z discs toward the center of the sarcomere. Due to the resultant overlapping of thick and thin filaments, the I bands and H zones disappear, but the A bands maintain their width. The sarcoplasm houses **mitochondria** (m) preferentially located, glycogen granules (*arrowhead*), as well as a specialized system of sarcoplasmic reticulum and T tubules, forming **triads** (T). In mammalian skeletal muscle, triads are positioned at the junction of the I and A bands. (Courtesy of Dr. J. Strum.)

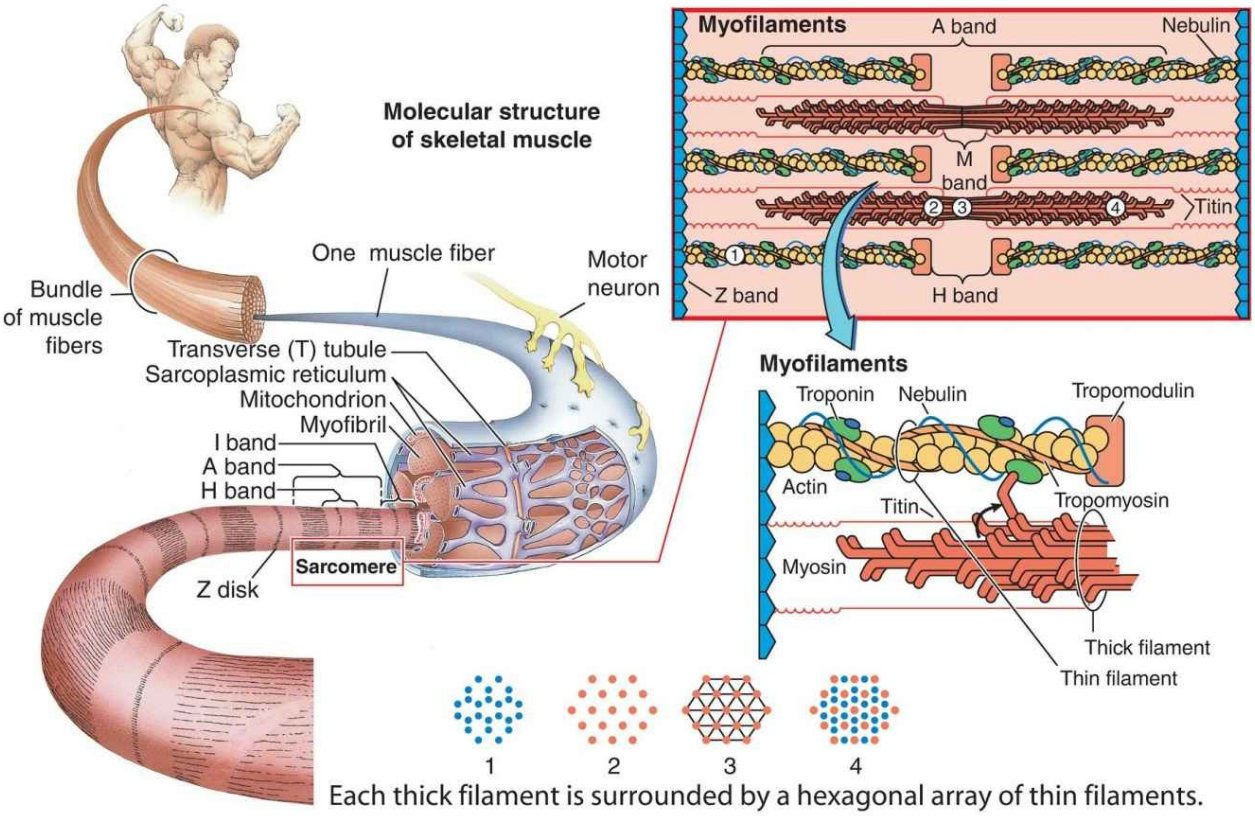

KEY

A	A band	**MD**	M disc	**TM**	thick myofilament
H	H zone	**S**	sarcomere	**Z**	Z disc
I	I band	**T**	triad		
M	mitochondrion	**tM**	thin myofilament		

FIGURE 1

FIGURE 2

PLATE 6-3 Myoneural Junction, Light and Electron Microscopy

FIGURE 1 Myoneural junction. Lateral view. Paraffin section. ×540.

This view of the myoneural junction clearly displays the **myelinated nerve fiber** (MN) approaching the **skeletal muscle fiber** (SM). The **A bands** (A) and **I bands** (I) are well delineated, but the Z discs are not observable in this preparation. As the axon nears the muscle cell, it loses its myelin sheath and continues on as a **nonmyelinated axon** (nMN) but retains its Schwann cell envelope. As the axon reaches the muscle cell, it terminates as a **motor end plate** (MEP), overlying the sarcolemma of the muscle fiber. Although the sarcolemma is not visible in light micrographs, such as this one, its location is

clearly approximated due to its associated basal lamina and reticular fibers.

FIGURE 2 Myoneural junction. Surface view. Paraffin section. ×540.

This view of the myoneural junction demonstrates, as in the previous figure, that as the axon reaches the vicinity of the **skeletal muscle fiber** (SM), it loses its **myelin sheath** (*arrow*). The axon terminates, forming a **motor end plate** (MEP), composed of a few clusters of numerous small swellings (*arrowhead*) on the sarcolemma of the skeletal muscle fiber. Although it is not apparent in this light micrograph, the motor end plate is located in a slight depression on the skeletal muscle fiber, and the plasma membranes of the two structures do not contact each other. Figure 3 clearly demonstrates the morphology of such a synapse.

FIGURE 3 Myoneural junction. Rat. Electron microscopy. ×15,353.

This electron micrograph is of a myoneural junction taken from the diaphragm muscle of a rat. Observe that the **axon** (ax) loses its myelin sheath, but the **Schwann cell** (sc) continues, providing a protective cover for the nonsynaptic surface of the **end foot** or **nerve terminal** (nt). The myelinated sheath ends in typical paranodal loops at the terminal heminode. The nerve terminal possesses **mitochondria** (m) and numerous clear synaptic vesicles. The margins of the 50-nm primary synaptic cleft are indicated by *arrowheads*. Postsynaptically, the **junctional folds** (j), many **mitochondria** (m), and portions of a **nucleus** (n) and **sarcomere** (s) are apparent in the skeletal muscle fiber. (Courtesy of Dr. C. S. Hudson.)

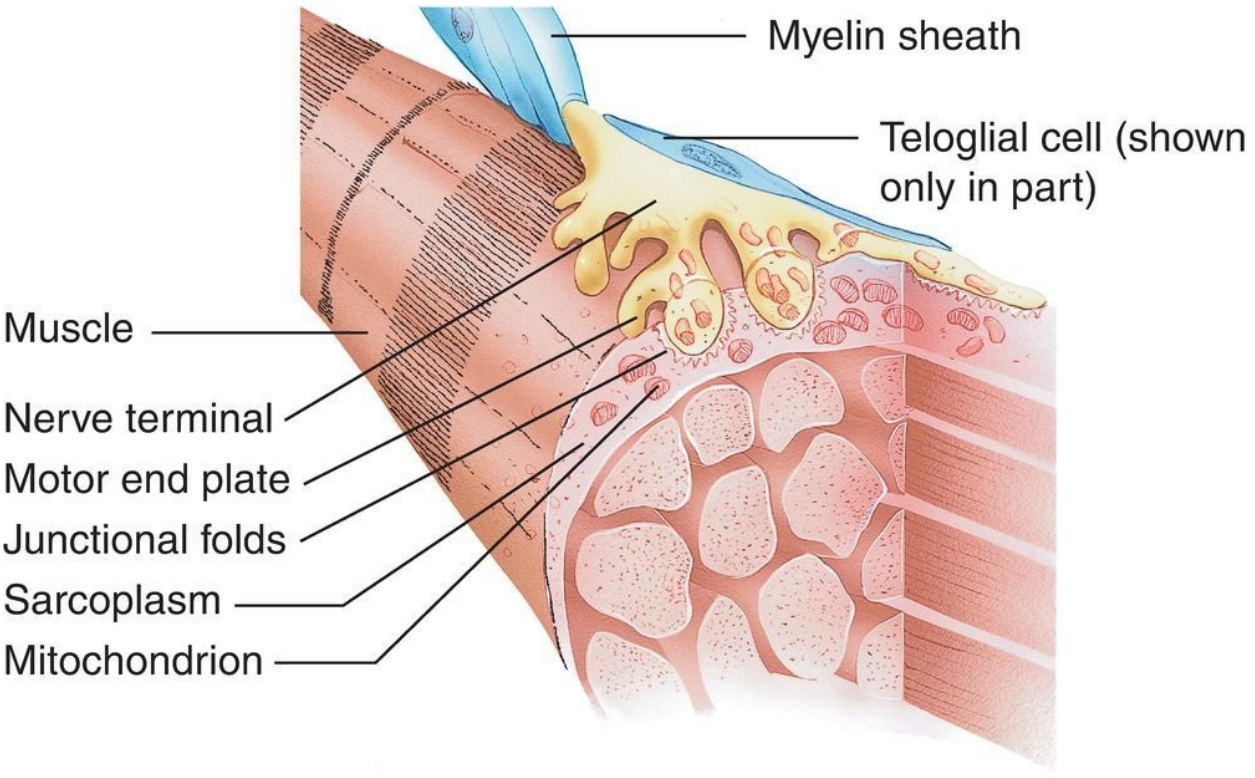

Myoneural junction

KEY

A	A band	**MEP**	motor end plate	**s**	sarcomere
ax	Axon	**MN**	myelinated nerve fiber	**sc**	Schwann cell
I	I band	**n**	nucleus	**SM**	skeletal muscle fiber
j	junctional fold	**nMN**	nonmyelinated axon		
m	mitochondria	**nt**	nerve terminal		

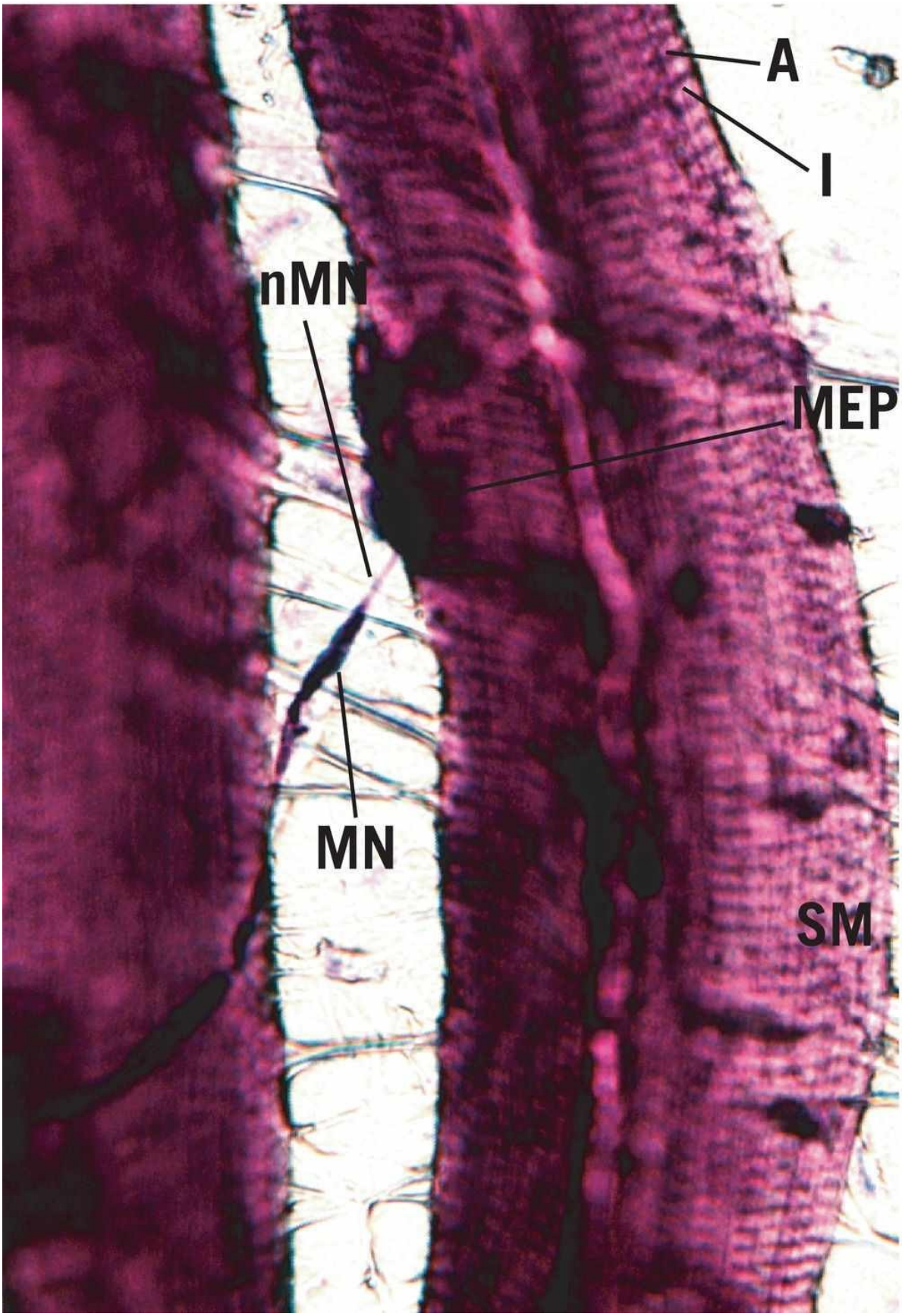
A
I
nMN
MEP
MN
SM

FIGURE 1

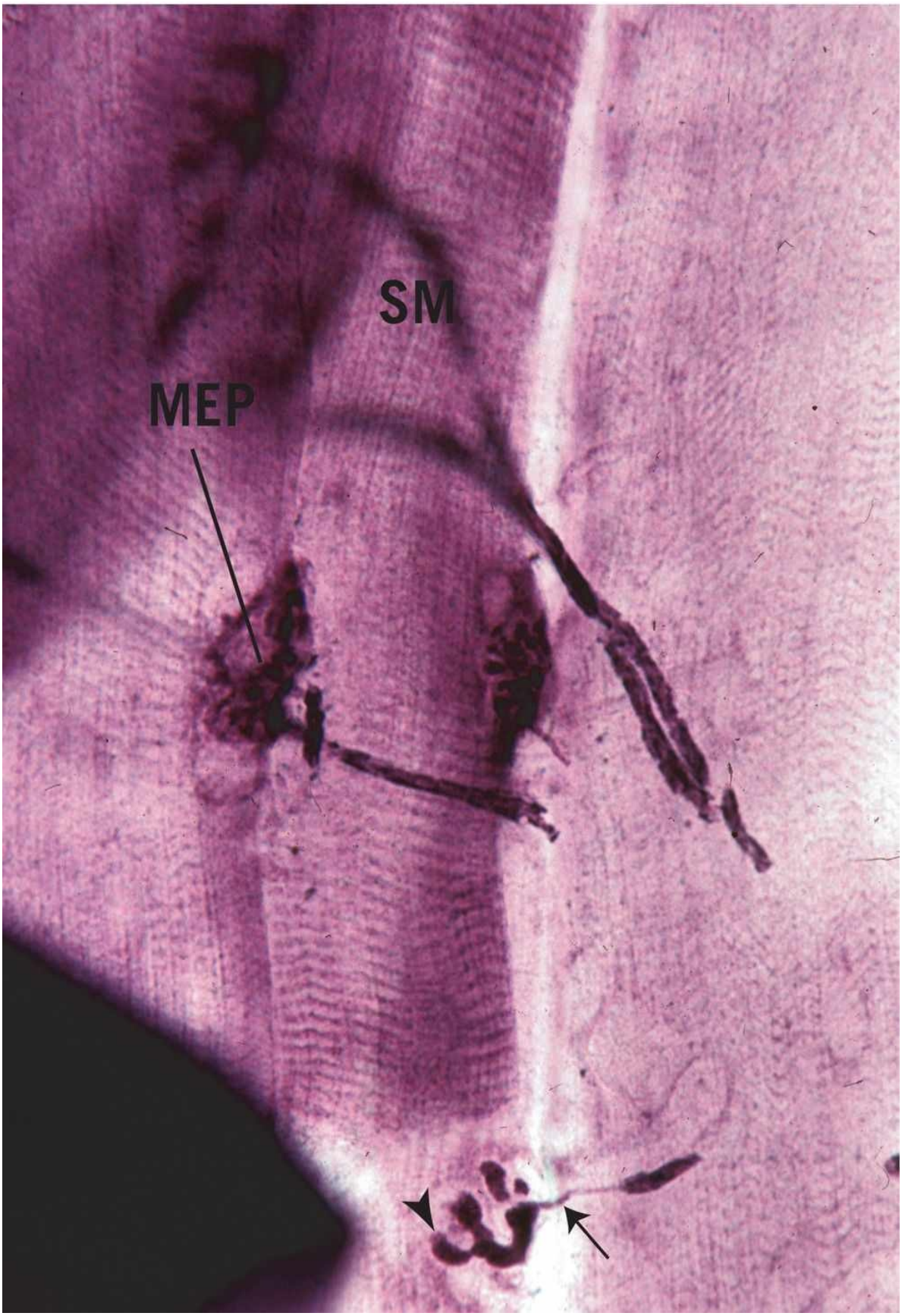
SM
MEP

FIGURE 2

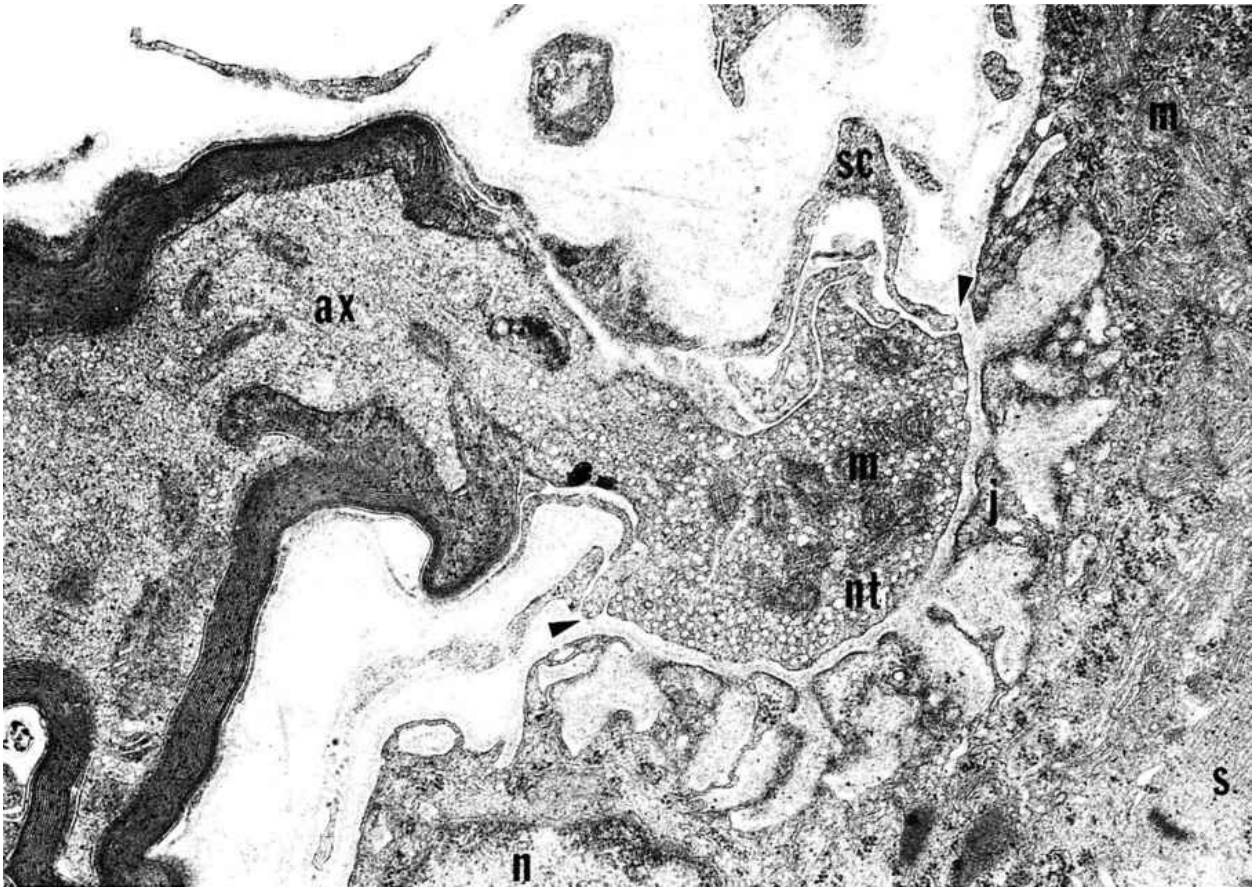

FIGURE 3

PLATE 6-4 Myoneural Junction, Scanning Electron Microscopy

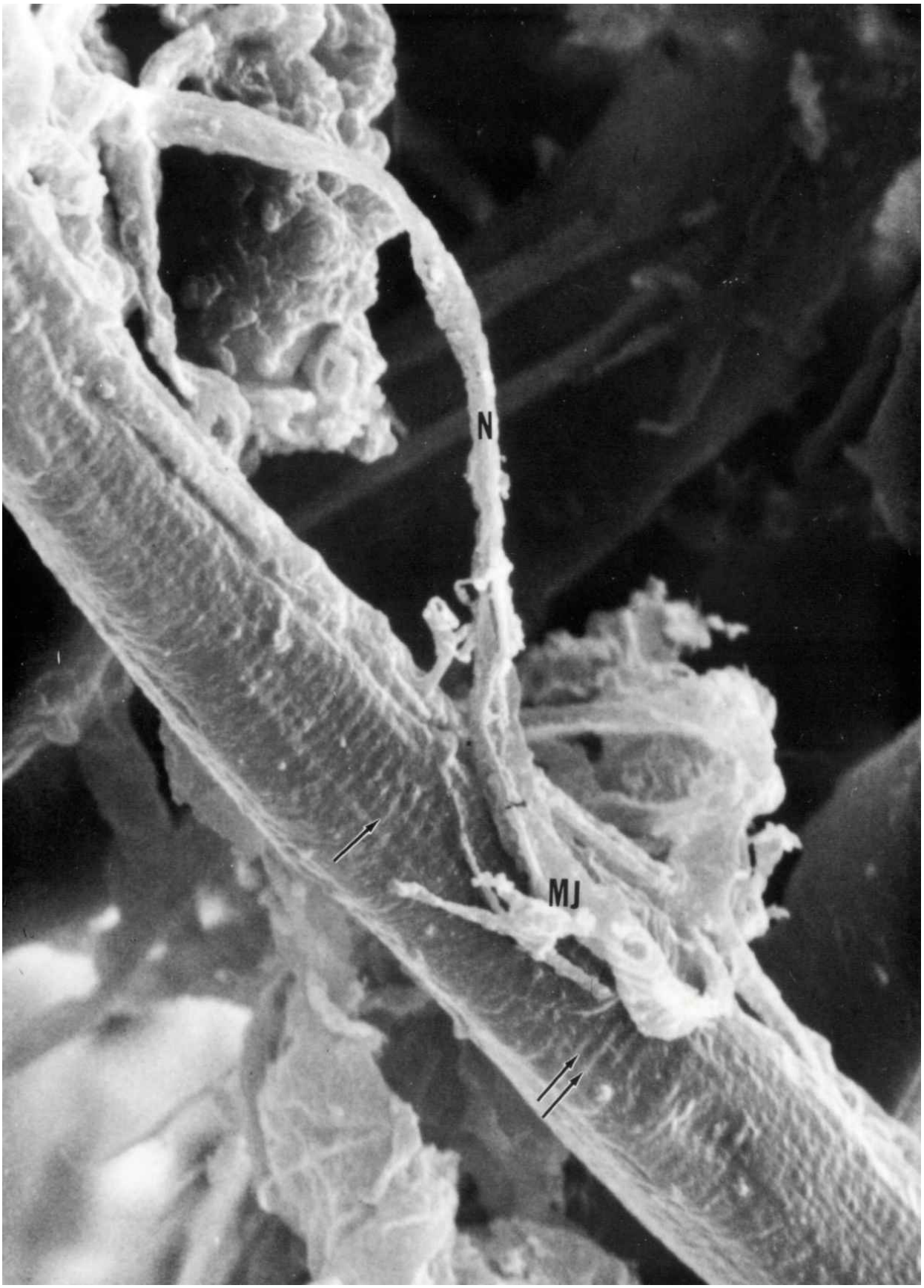
N
MJ

FIGURE 1

FIGURE 1 Myoneural junction. Tongue. Cat. Scanning electron microscopy. ×2,610.

The striations (*arrows*) of an isolated skeletal muscle fiber are clearly evident in this scanning electron micrograph. Note the **nerve** (N) "twig", which loops up and makes contact with the muscle at the **myoneural junction** (MJ). (Courtesy of Dr. L. Litke.)

PLATE 6-5 Muscle Spindle, Light and Electron Microscopy

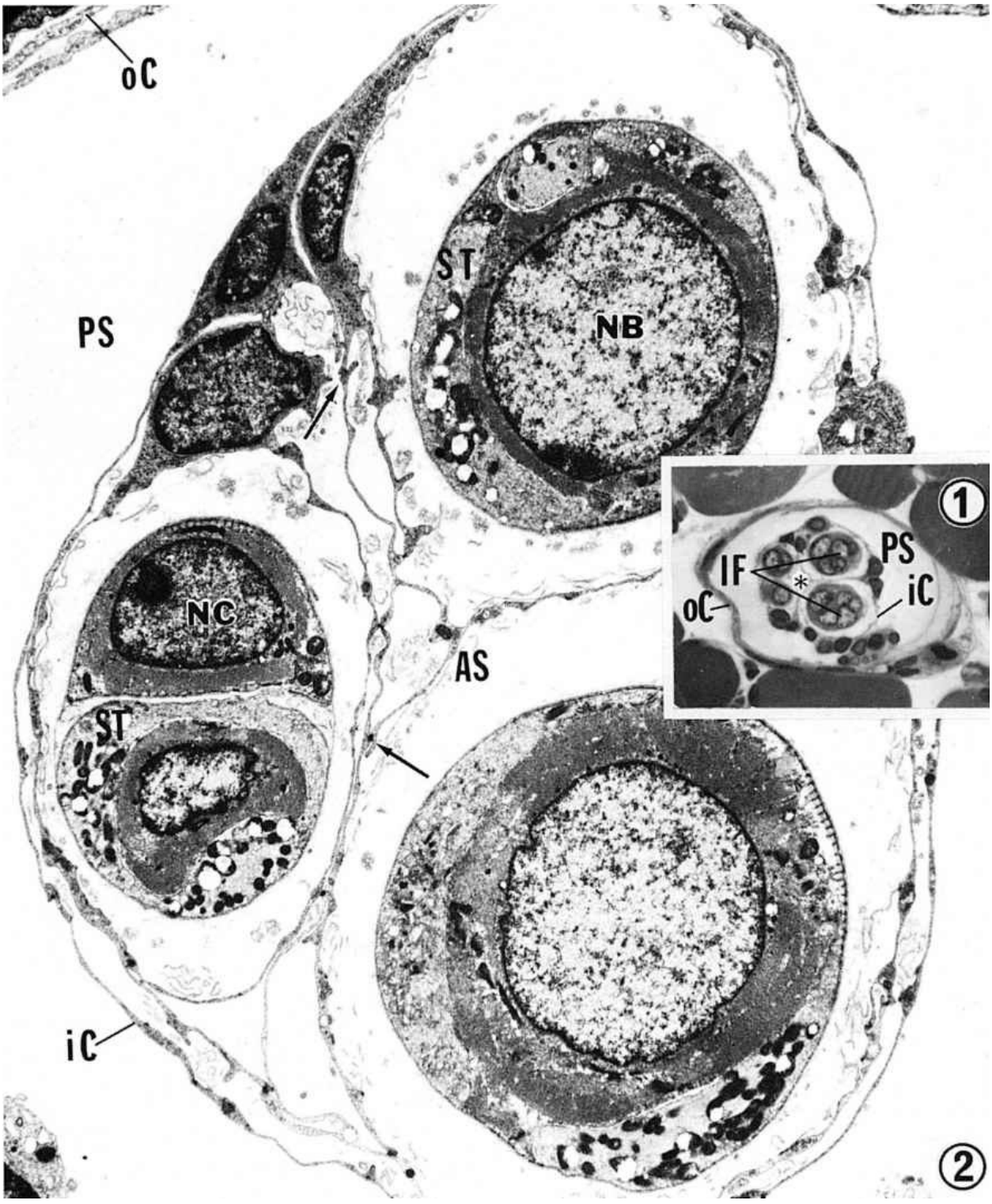

FIGURE 1 and 2

FIGURE 1 Muscle spindle. Mouse. Plastic section. ×436.

Observe that the **outer** (oC) and **inner capsules** (iC) of the muscle spindle define the outer **peraxial space** (PS) and the inner **axial space** (*asterisk*). The inner capsule forms an envelope around the **intrafusal fibers** (IF). (From Ovalle W, Dow P. Comparative ultrastructure of the inner capsule of the muscle spindle and the tendon organ. Am J Anat 1983;166:343–357.)

FIGURE 2 Muscle spindle. Mouse. Electron microscopy. ×6,300.

Parts of the **outer capsule** (oC) may be observed at the corners of this electron micrograph. The **periaxial space** (PS) surrounds the slender **inner capsule** (iC), whose component cells form attenuated branches, subdividing the **axial space** (AS) into several compartments for the **nuclear chain** (NC) and **nuclear bag** (NB) intrafusal fibers and their corresponding **sensory terminals** (ST). Note that the attenuated processes of the inner capsule cells establish contact with each other (*arrows*). (From Ovalle W, Dow P. Comparative ultrastructure of the inner capsule of the muscle spindle and the tendon organ. Am J Anat 1983;166:343–357.)

PLATE 6-6 Smooth Muscle

FIGURE 1 Smooth muscle. l.s. Monkey. Plastic section. ×270.

The longitudinal section of smooth muscle in this photomicrograph displays long fusiform **smooth muscle cells** (sM) with centrally located, elongated **nuclei** (N). Since the muscle fibers are arranged in staggered arrays, they can be packed very closely, with only a limited amount of intervening **connective tissue** (CT). Using hematoxylin and eosin, the nuclei appear bluish, whereas the cytoplasm stains a light pink. Each smooth muscle cell is surrounded by a basal lamina and reticular fibers, neither of which is evident in this figure. Capillaries are housed in the connective tissue separating bundles of smooth muscle fibers. The *boxed area* is presented at a higher magnification in Figure 2.

FIGURE 2 Smooth muscle. l.s. Monkey. Plastic section. ×540.

This photomicrograph is a higher magnification of the *boxed area* of Figure 1. Observe that the **nuclei** (N) of the smooth muscle fibers are long, tapered structures located in the center of the cell. The widest girth of the nucleus is almost as wide as the muscle fiber. However, the length of the fiber is much greater than that of the nucleus. Note also that any line drawn perpendicular to the direction of the fibers will intersect only a few of the nuclei. Observe the difference between the **connective tissue** (CT) and **smooth muscle** (sM). The smooth muscle cytoplasm stains darker and appears smooth relative to the paleness and rough-appearing texture of the connective tissue. Observe **capillaries** (C) located in the connective tissue elements between bundles of muscle fibers. *Inset*. **Smooth muscle. Contracted. l.s. Monkey. Plastic section.** ×540. This longitudinal section of smooth muscle during contraction displays the characteristic corkscrew-shaped **nuclei** (N) of these cells.

FIGURE 3 Smooth muscle. Uterine myometrium. x.s. Monkey. Plastic section. ×270.

The myometrium of the uterus consists of interlacing bundles of smooth muscle fibers, surrounded by **connective tissue** (CT) elements. Note that some of these bundles are cut in longitudinal section (1), others are sectioned transversely (2), and still others are cut obliquely (3). At low magnifications, such as in this photomicrograph, the transverse sections present a haphazard arrangement of dark **nuclei** (N) in a lightly staining region. With practice, it will become apparent that these nuclei are intracellular and that the pale circular regions represent smooth muscle fibers sectioned transversely. Note the numerous **blood vessels** (BV) traveling in the connective tissue between the smooth muscle bundles.

FIGURE 4a Smooth muscle. x.s. Monkey. Plastic section. ×540.

To understand the three-dimensional morphology of smooth muscle as it appears in two dimensions, refer to Figure 2 directly above this photomicrograph. Once again, note that the muscle fibers are much longer than their nuclei and that both structures are spindle shaped, being tapered at both ends. Recall also that at its greatest girth, the nucleus is almost as wide as the cell. In transverse section, this would appear as a round nucleus surrounded by a rim of cytoplasm (*asterisk*). If

the nucleus is sectioned at its tapered end, merely a small dot of it would be present in the center of a large muscle fiber (*double asterisks*). Sectioned anywhere between these two points, the nucleus would have varied diameters in the center of a large muscle cell. Additionally, the cell may be sectioned in a region away from its nucleus, where only the sarcoplasm of the large muscle cell would be evident (*triple asterisks*). Moreover, if the cell is sectioned at its tapered end, only a small circular profile of sarcoplasm is distinguishable (*arrowhead*). Therefore, in transverse sections of smooth muscle, one would expect to find only few cells containing nuclei of various diameters. Most of the field will be closely packed profiles of sarcoplasm containing no nuclei.

FIGURE 4b Smooth muscle. Duodenum. Monkey. Plastic section. ×132.

This photomicrograph of the duodenum demonstrates the **glandular portion** (G) with its underlying **connective tissue** (CT). Deep to the connective tissue, note the two smooth muscle layers, one of which is sectioned longitudinally (1) and the other transversely (2).

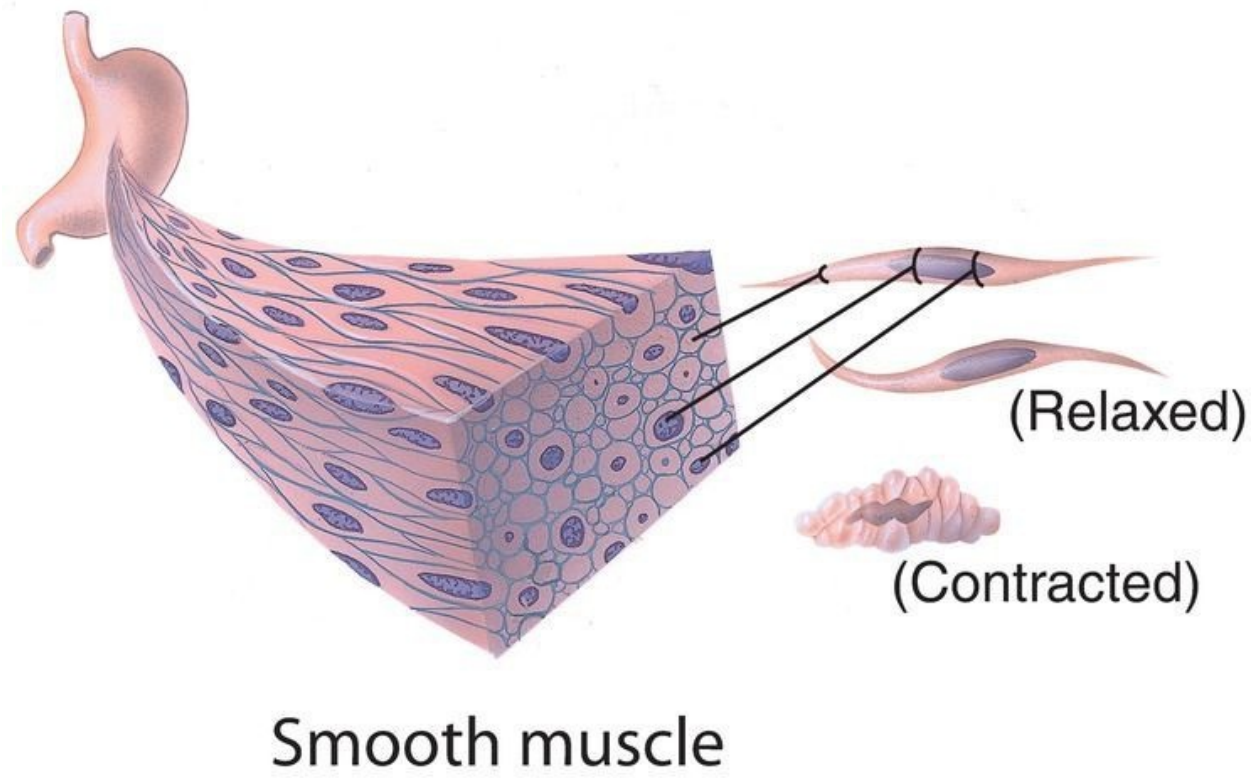

KEY

BV	blood vessel	**CT**	connective tissue	**N**	nucleus
C	capillary	**G**	glandular portion	**sM**	smooth muscle cell

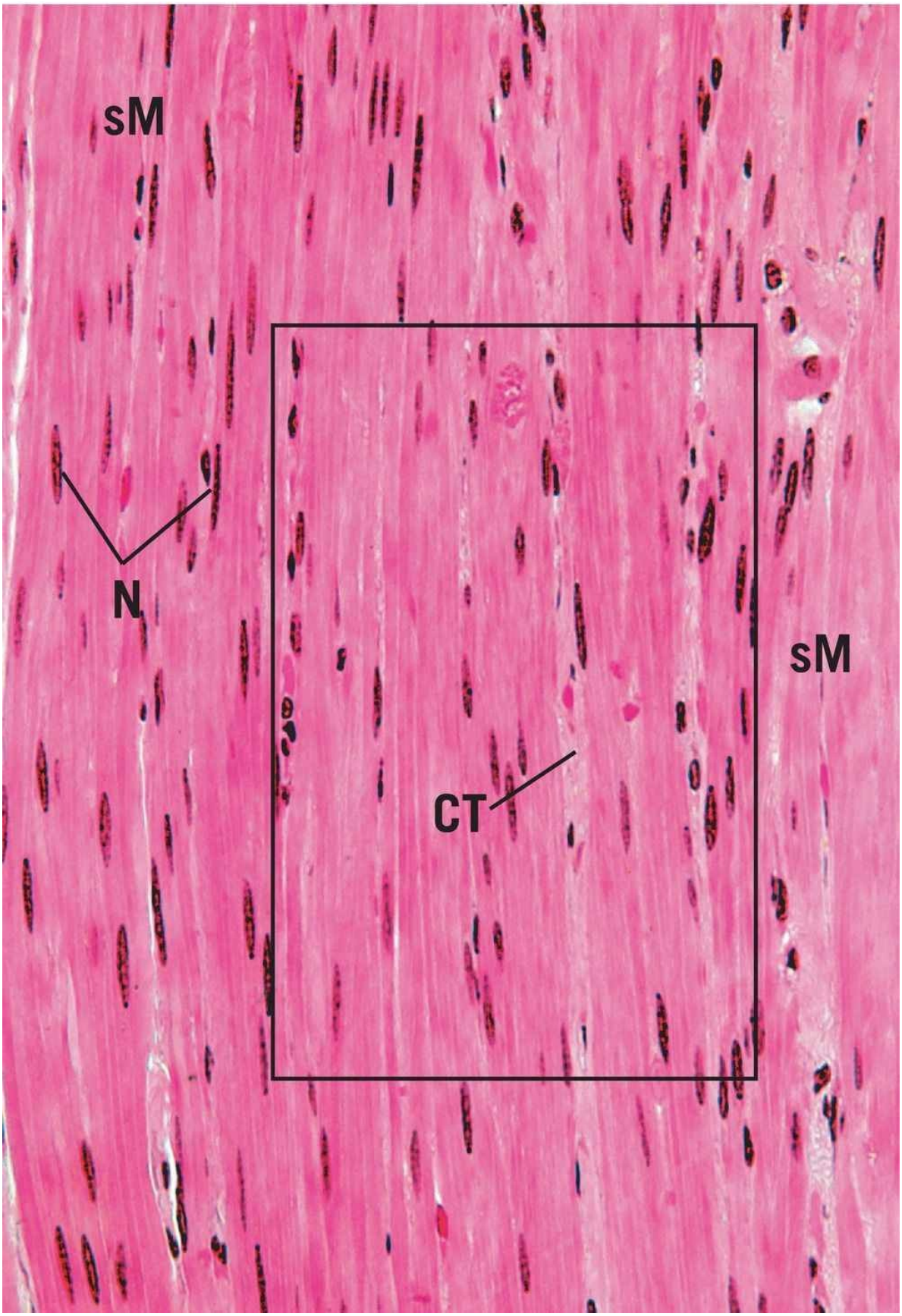
sM
N
sM
CT

FIGURE 1

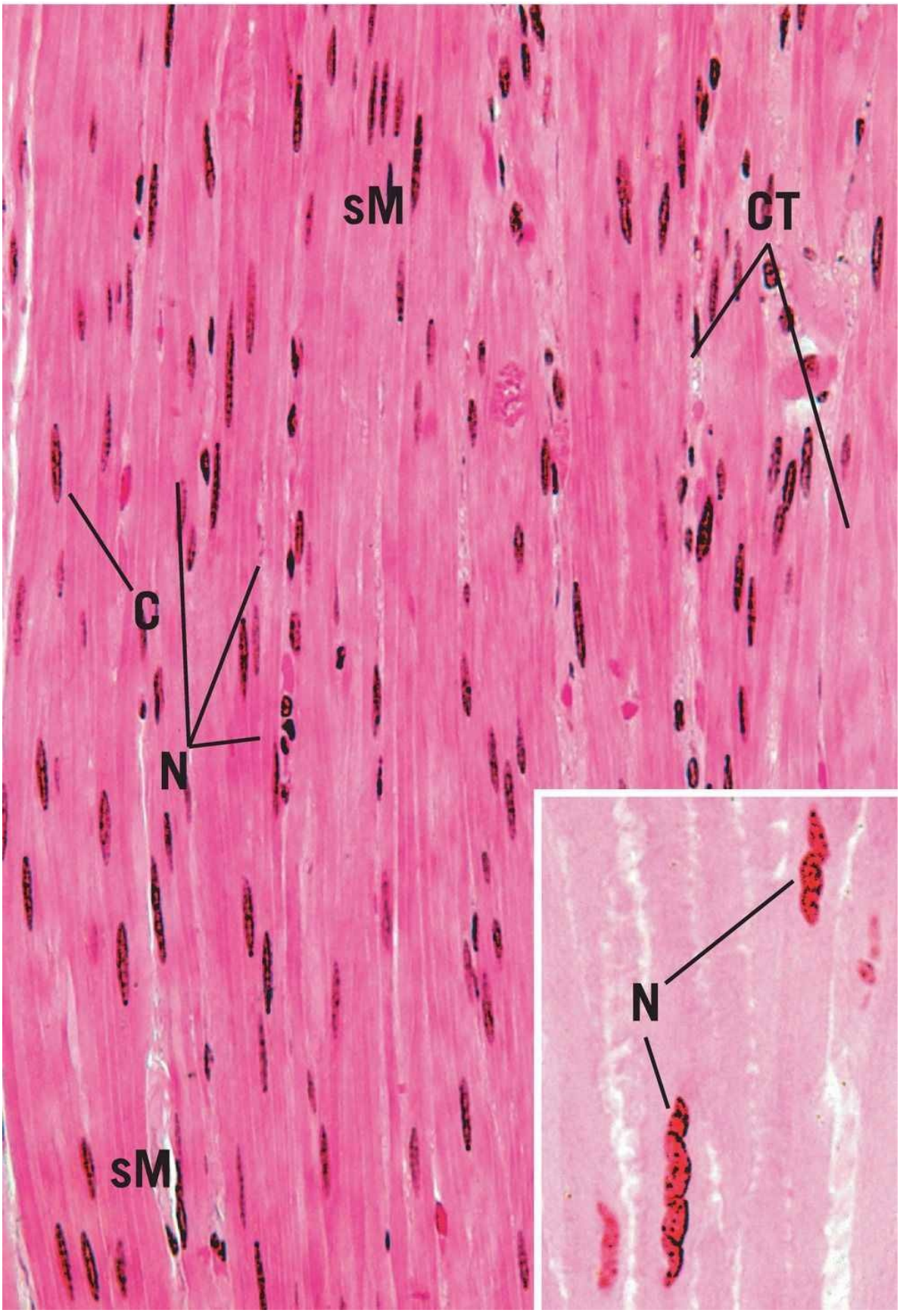
sM
CT
C
N
sM
N

FIGURE 2

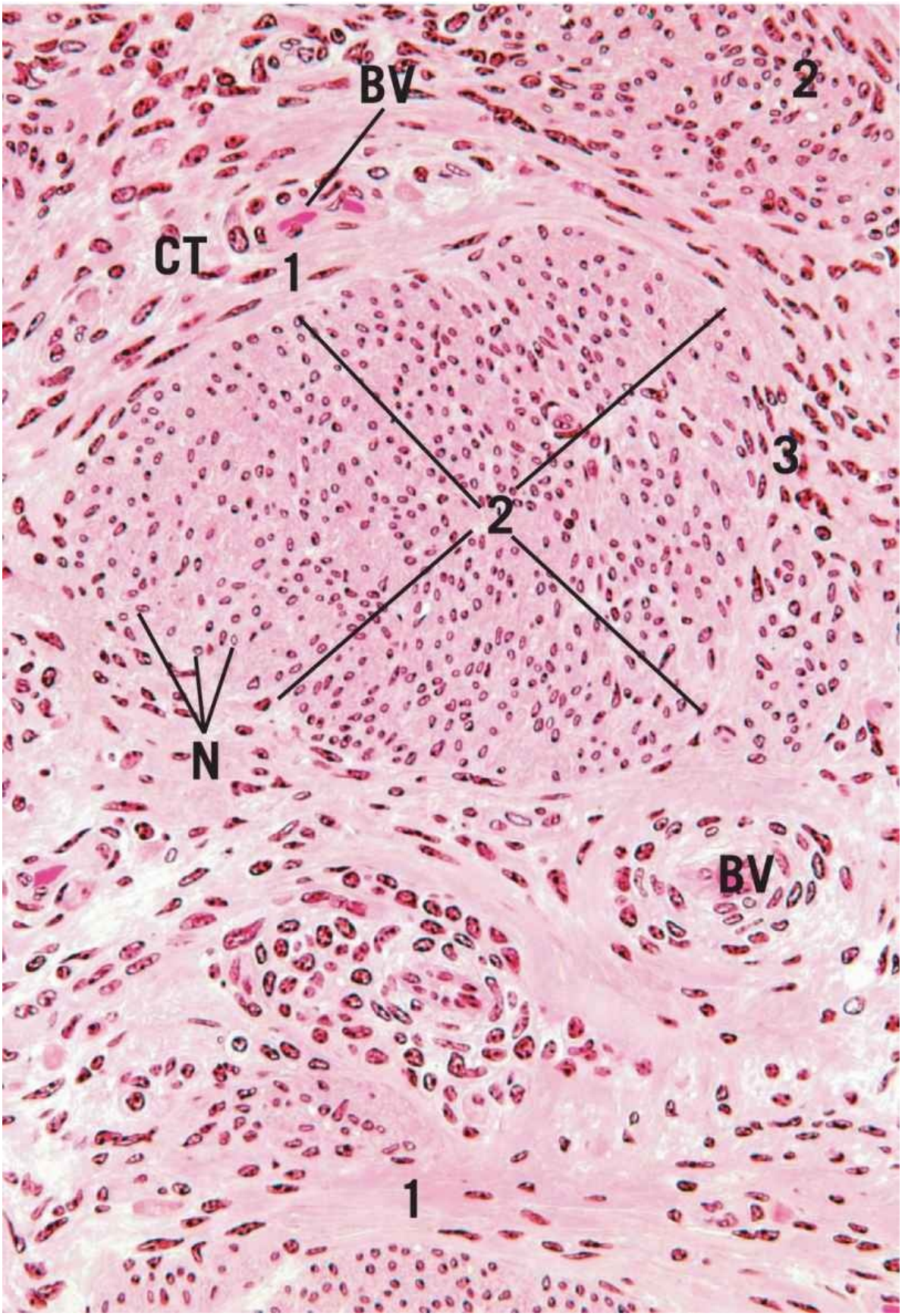
BV
2
CT
1
3
2
N
BV
1

FIGURE 3

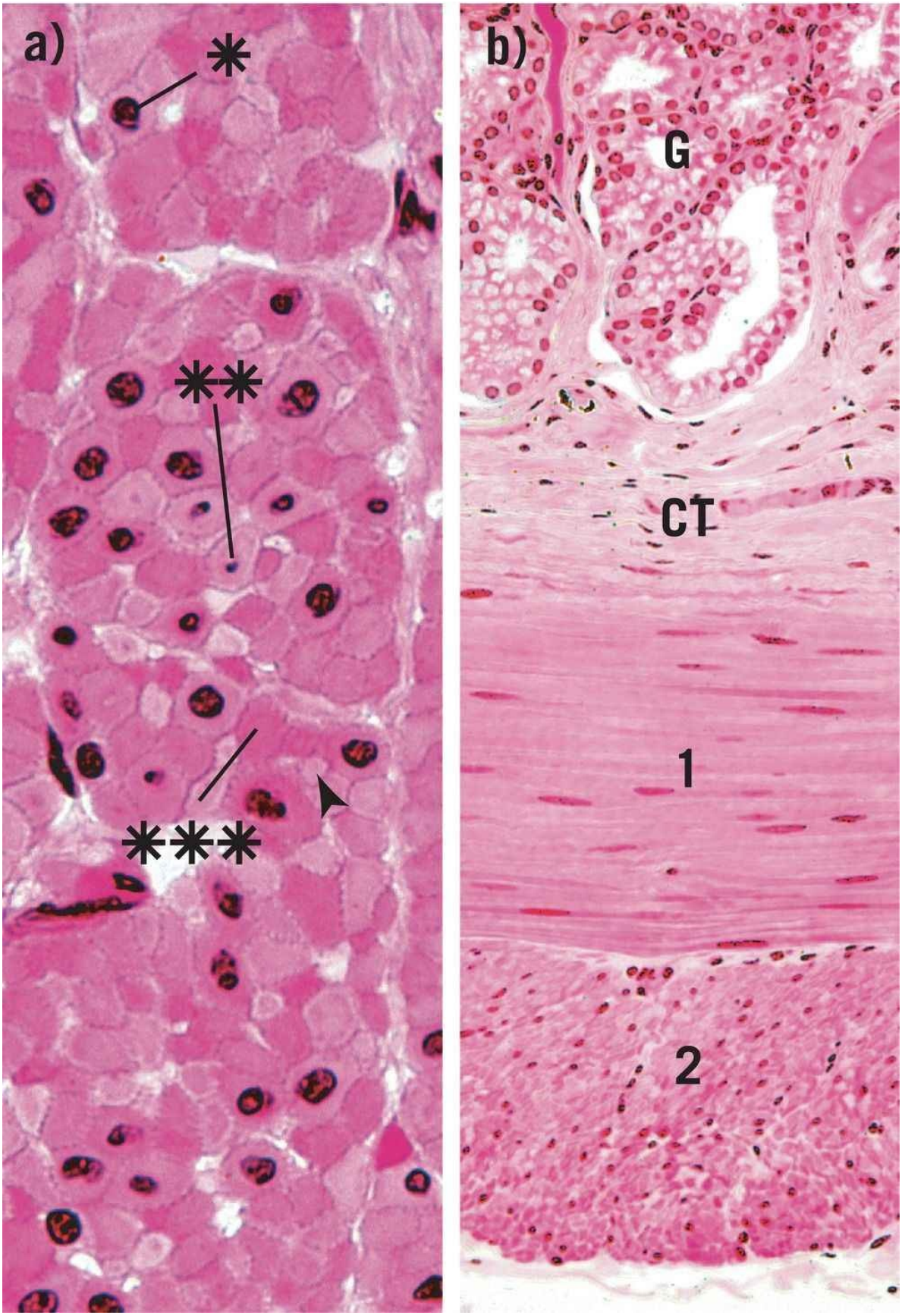
a)
*
**
***
b)
G
CT
1
2

FIGURE 4

PLATE 6-7 Smooth Muscle, Electron Microscopy

FIGURE 1 Smooth muscle. l.s. Mouse. Electron microscopy. ×15,120.

Smooth muscle does not display cross-bandings, transverse tubular systems, or the regularly arranged array of myofilaments characteristic of striated muscle. However, smooth muscle does possess myofilaments that, along with a system of intermediate filaments, are responsible for its contractile capabilities. Moreover, the plasma membrane appears to possess the functional, if not the structural, aspects of the T tubule. Observe that each smooth muscle is surrounded by an **external lamina** (EL), which is similar in appearance to basal lamina of epithelial cells. The **sarcolemma** (SL) displays the presence of numerous pinocytotic-like invaginations, the **caveolae** (Ca), which are believed to act as T tubules of striated muscles in conducting impulses into the interior of the fiber. Some suggest that they may also act in concert with the sarcoplasmic reticulum in modulating the availability of calcium ions. The cytoplasmic aspect of the sarcolemma also displays the presence of **dense bodies** (DB), which are indicative of the attachment of **intermediate microfilaments** (IM) at that point. Dense bodies, composed of α-actinin (Z disc protein found in striated muscle), are also present in the sarcoplasm (*arrows*). The **nucleus** (N) is centrally located, and, at its pole, **mitochondria** (m) are evident. Actin and myosin are also present in smooth muscle but cannot be identified with certainty in longitudinal sections. Parts of a second smooth muscle fiber may be observed to the left of the cell described. A small **capillary** (C) is evident in the lower right-hand corner. Note the **adherens junctions** (AJ) between the two epithelial cells, one of which presents a part of its **nucleus** (N).

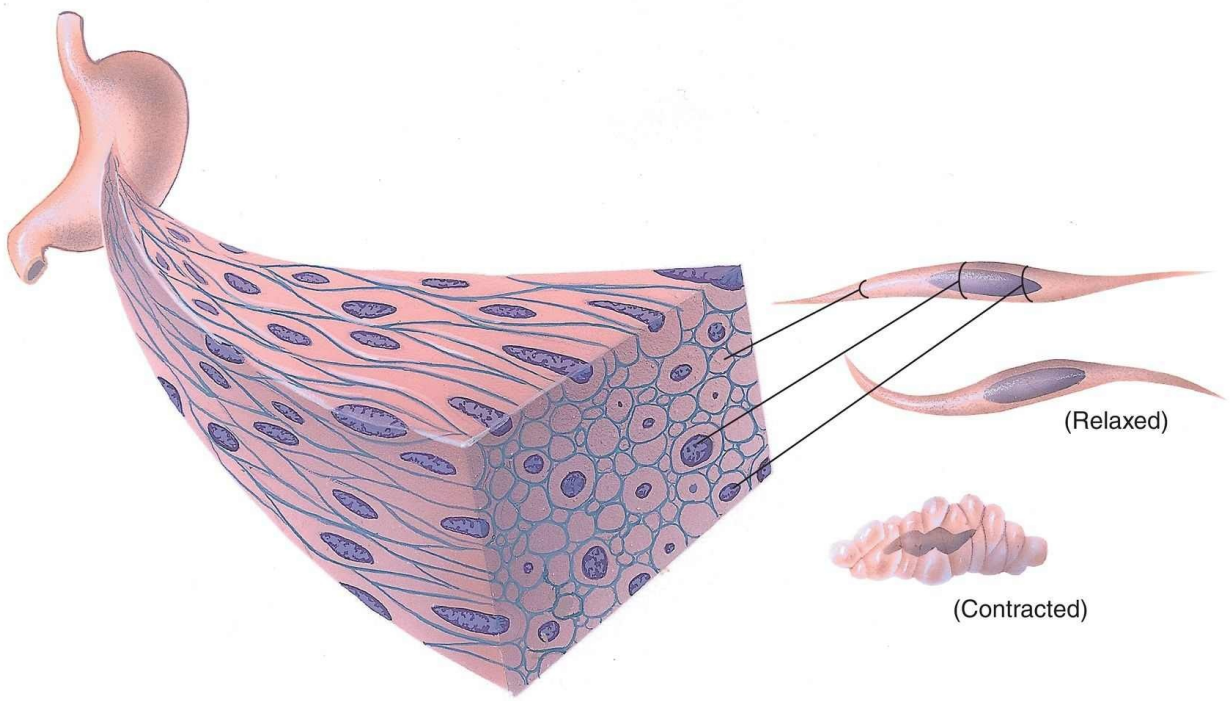

Smooth muscle

KEY

AJ	adherens junction	**DB**	dense body	**m**	mitochondrion
C	capillary	**EL**	external lamina	**N**	nucleus
Ca	caveola	**IM**	intermediate filament	**SL**	sarcolemma

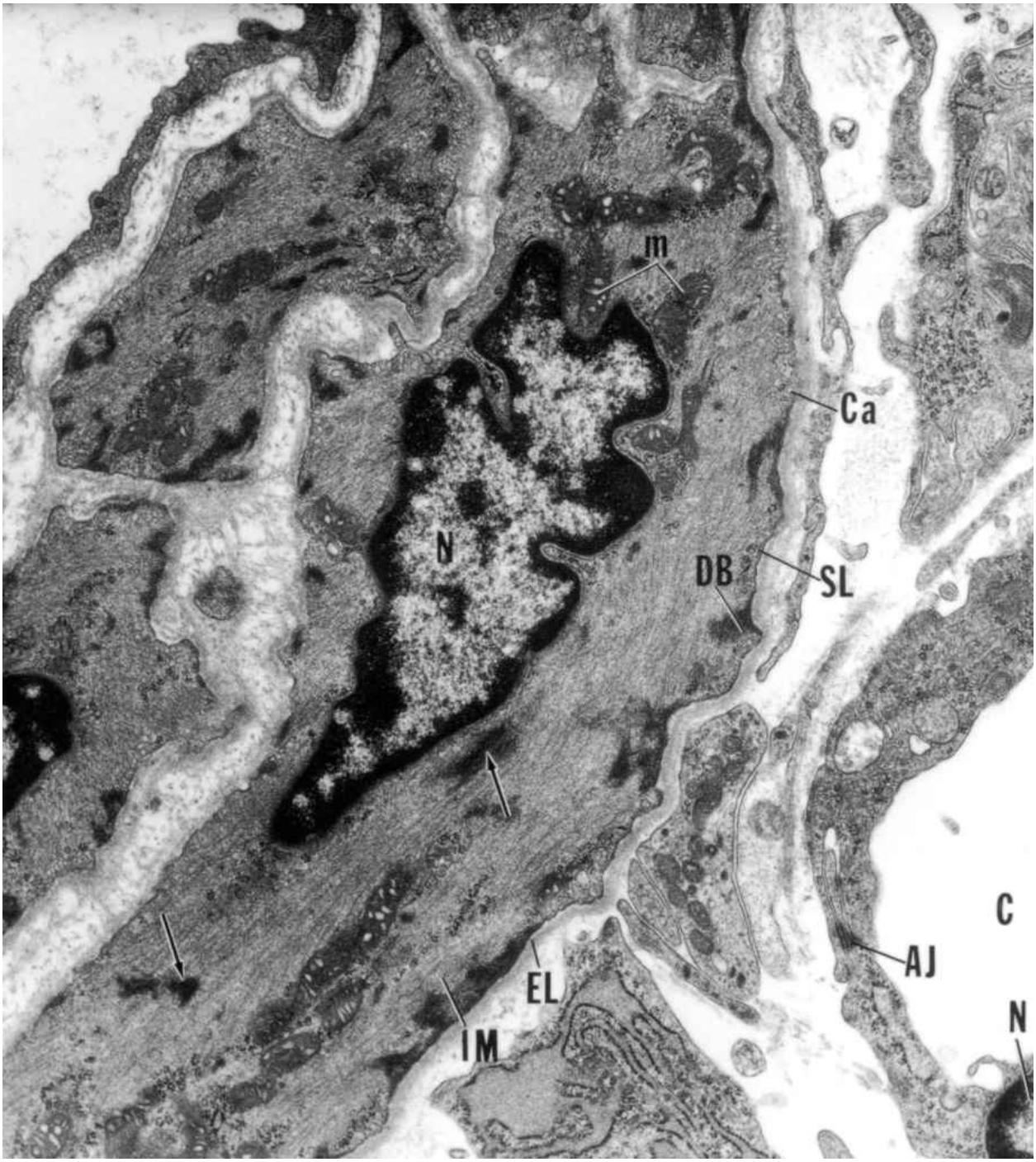

FIGURE 1

PLATE 6-8 Cardiac Muscle

FIGURE 1 Cardiac muscle. l.s. Human. Plastic section. ×270.

This low magnification of longitudinally sectioned cardiac muscle displays many of the characteristics of this muscle type. The branching of the fibers is readily apparent, as are the dark and light bands running transversely along the length of the fibers. Each muscle cell possesses a large, centrally located, oval **nucleus** (N), although occasional muscle cells may possess two nuclei. The **intercalated discs** (ID), indicating intercellular junctions between two cardiac muscle cells, clearly delineated in this photomicrograph, are not easily demonstrable in sections stained with hematoxylin and eosin. The intercellular spaces of cardiac muscle are richly endowed by blood vessels, especially capillaries. Recall that, in contrast to cardiac muscle, the long skeletal muscle fibers do not branch, their myofilaments parallel one another, their many nuclei are peripherally located, and they possess no intercalated discs. The *boxed area* appears at a higher magnification in Figure 2.

FIGURE 2 Cardiac muscle. l.s. Human. Plastic section. ×540.

This is a higher magnification of the *boxed area* of Figure 1. The branching of the fibers (*arrows*) is evident, and the cross-striations, I and A bands (*arrowheads*), are clearly distinguishable. The presence of **myofibrils** (M) within each cell is well displayed in this photomicrograph, as is the "step-like" appearance of the **intercalated discs** (ID). The oval, centrally located **nucleus** (N) is surrounded by a clear area usually occupied by mitochondria. The intercellular areas are richly supplied by **capillaries** (C) supported by slender connective tissue elements.

FIGURE 3 Cardiac muscle. x.s. Human. Plastic section. ×270.

Cross sections of cardiac muscle demonstrate polygon-shaped areas of **cardiac muscle fibers** (CM) with relatively large intercellular spaces whose rich **vascular supply** (BV) is readily evident. Note that the **nucleus** (N) of each muscle cell is located in the center, but not all cells display a nucleus. The clear areas in the center of some cells (*arrows*) represent the perinuclear regions at the poles of the nucleus. These regions are rich in sarcoplasmic reticulum, glycogen,

lipid droplets, and an occasional Golgi apparatus. The numerous smaller nuclei in the intercellular areas belong to endothelial and connective tissue cells. In contrast to cardiac muscle, cross sections of skeletal muscle fibers display a homogeneous appearance with peripherally positioned nuclei. The connective tissue spaces between skeletal muscle fibers display numerous (frequently collapsed) capillaries.

FIGURE 4 Cardiac muscle. x.s. Human. Plastic section. ×540.

At high magnifications of cardiac muscle in cross section, several aspects of this tissue become apparent. Numerous **capillaries** (C) and larger **blood vessels** (BV) abound in the connective tissue spaces. Note the **endothelial nuclei** (EN) of these vessels as well as the **white blood cells** (WBC) within the venule in the upper right-hand corner. **Nuclei** (N) of the muscle cells are centrally located, and the perinuclear clear areas (*arrow*) housing mitochondria are evident. The central clear zones at the nuclear poles are denoted by *asterisks*. Cross sections of myofibrils (*arrowheads*) are recognizable as numerous small dots of varying diameters within the sarcoplasm.

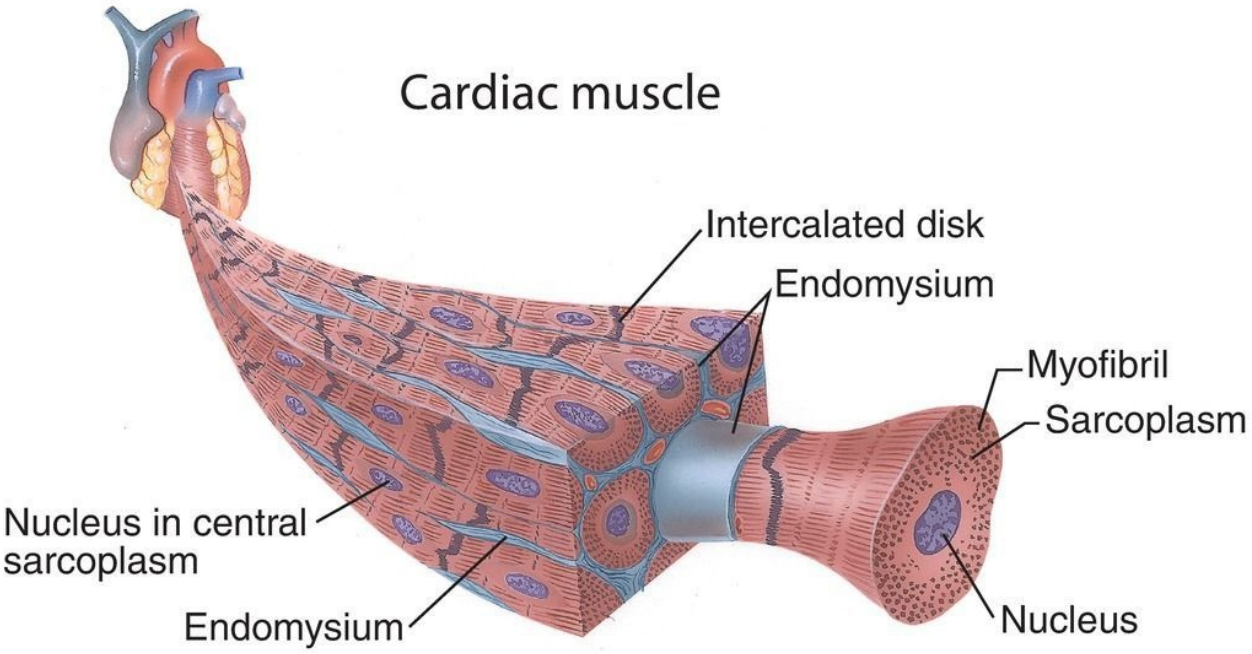

KEY

BV	blood vessel	**EN**	endothelial nucleus	**N**	nucleus
C	capillary	**ID**	intercalated disc	**WBC**	white blood cell
CM	cardiac muscle fiber	**M**	myofibril		

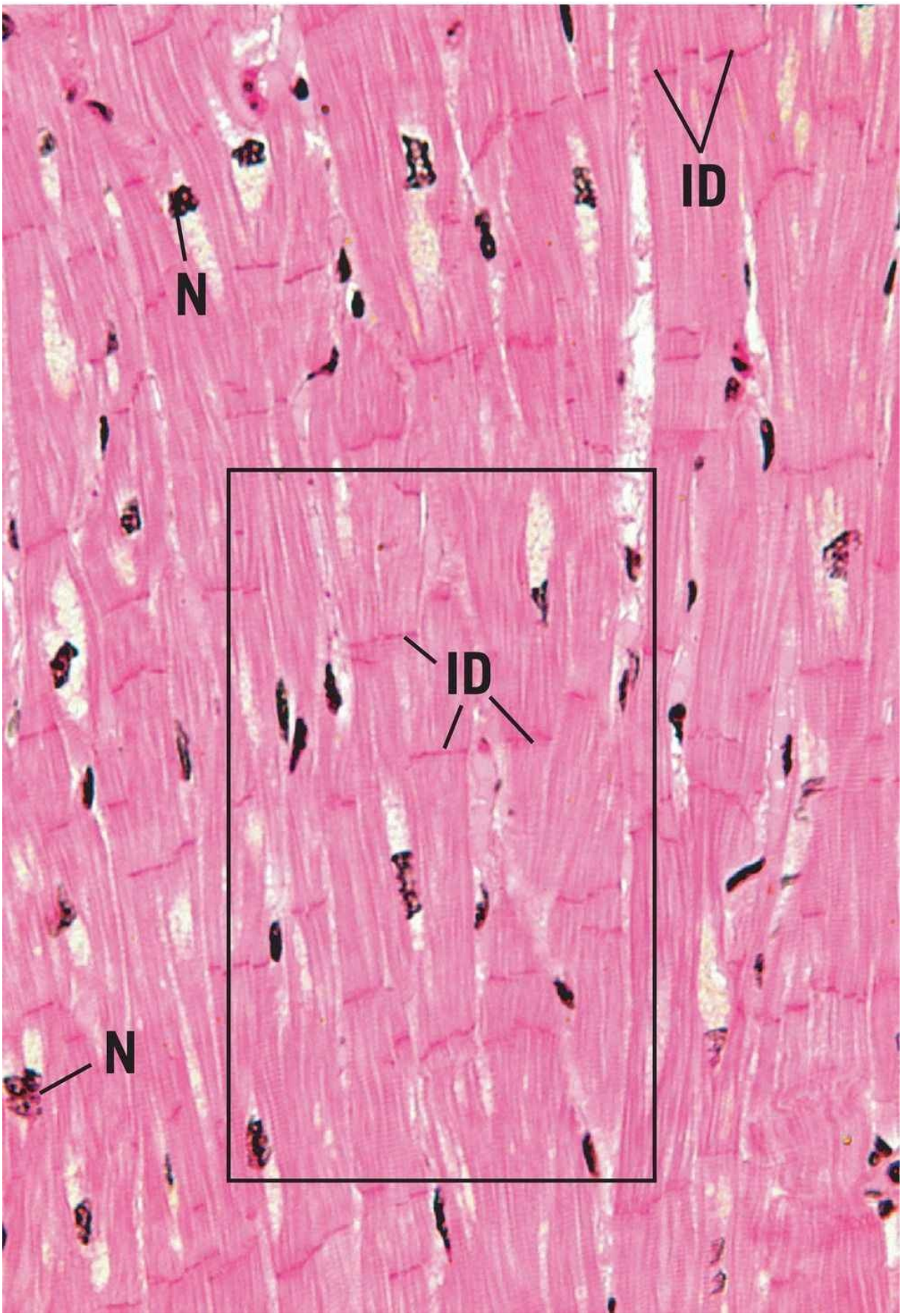
ID
N
ID
N

FIGURE 1

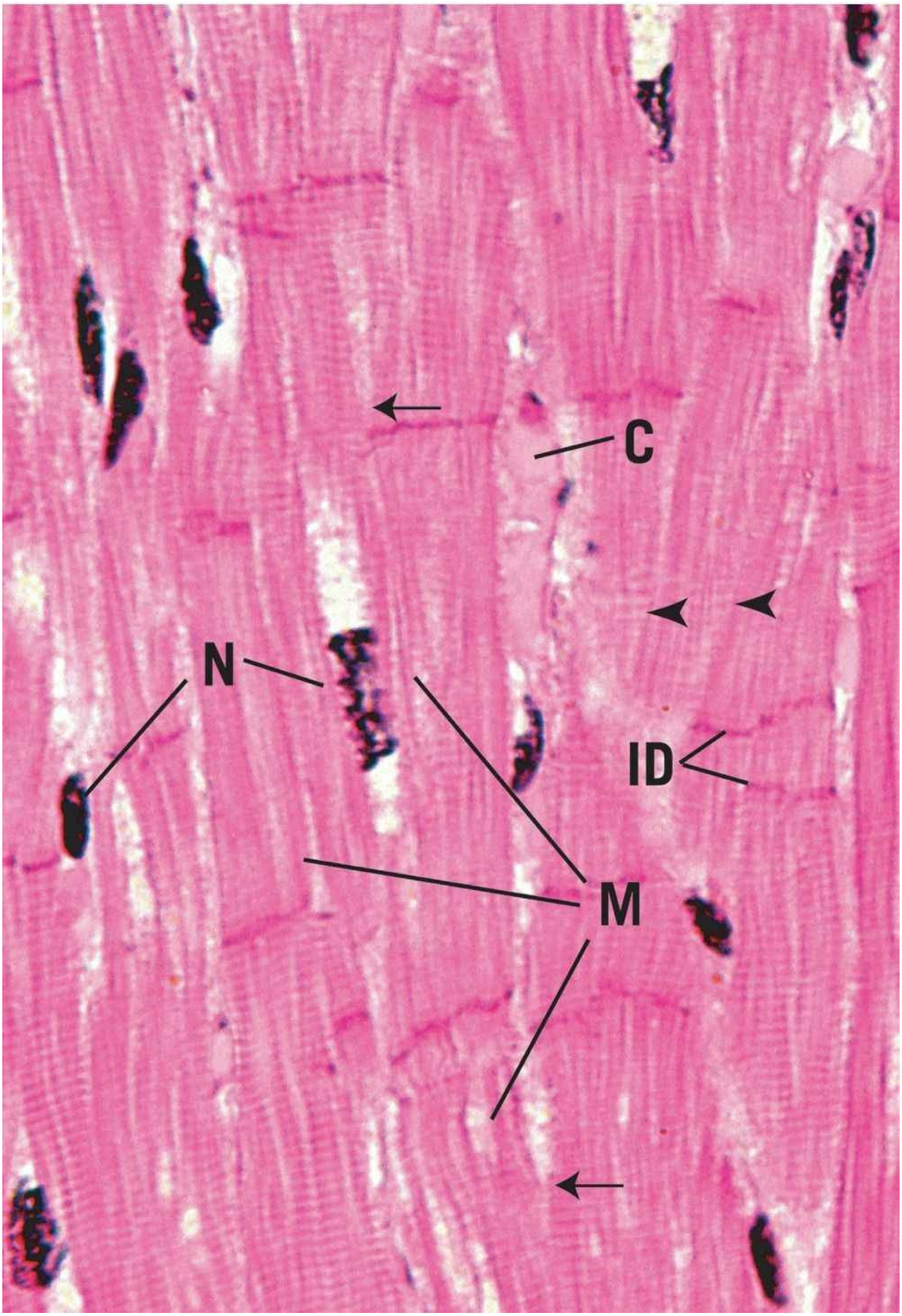
C
N
ID
M

FIGURE 2

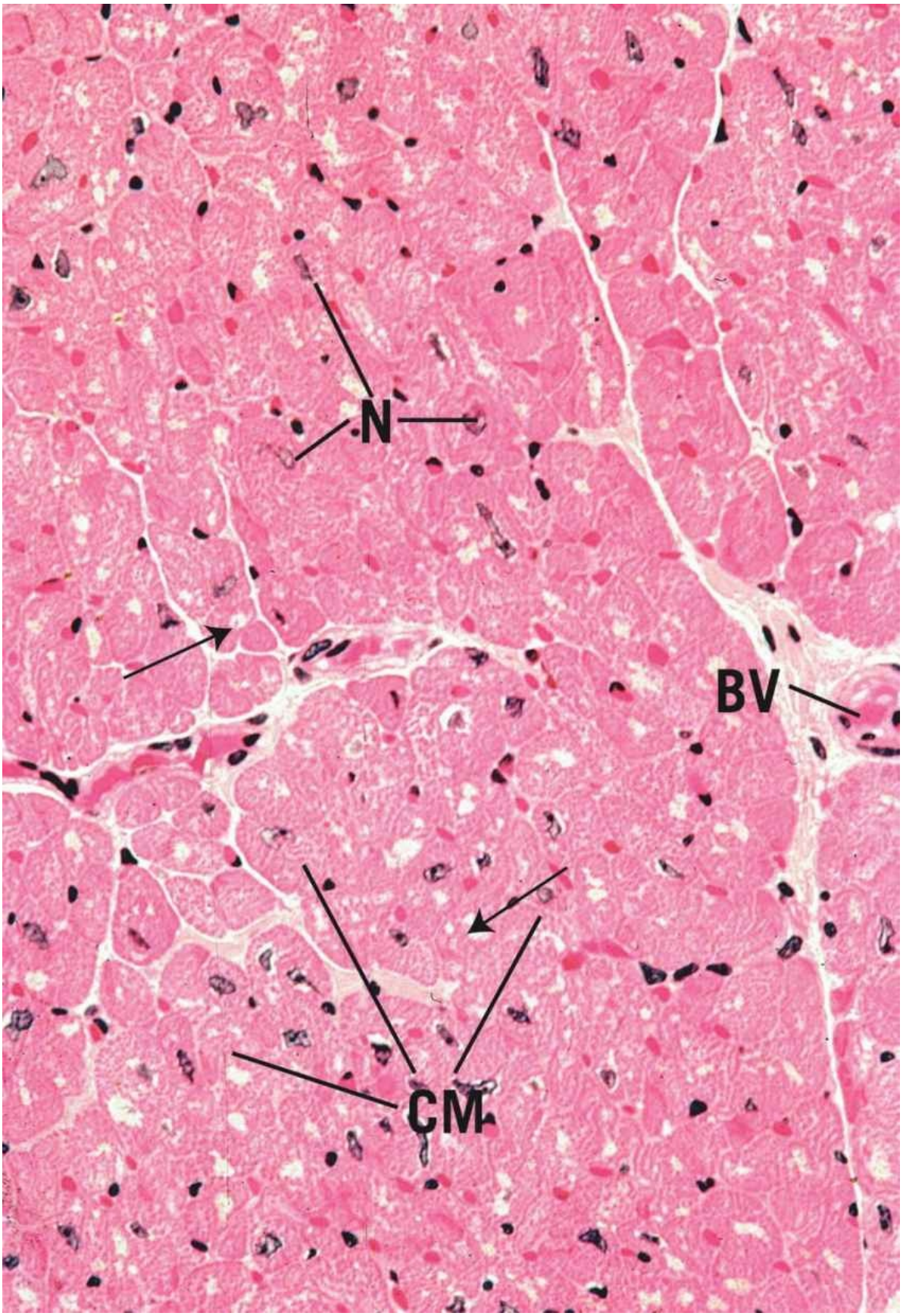
N
BV
CM

FIGURE 3

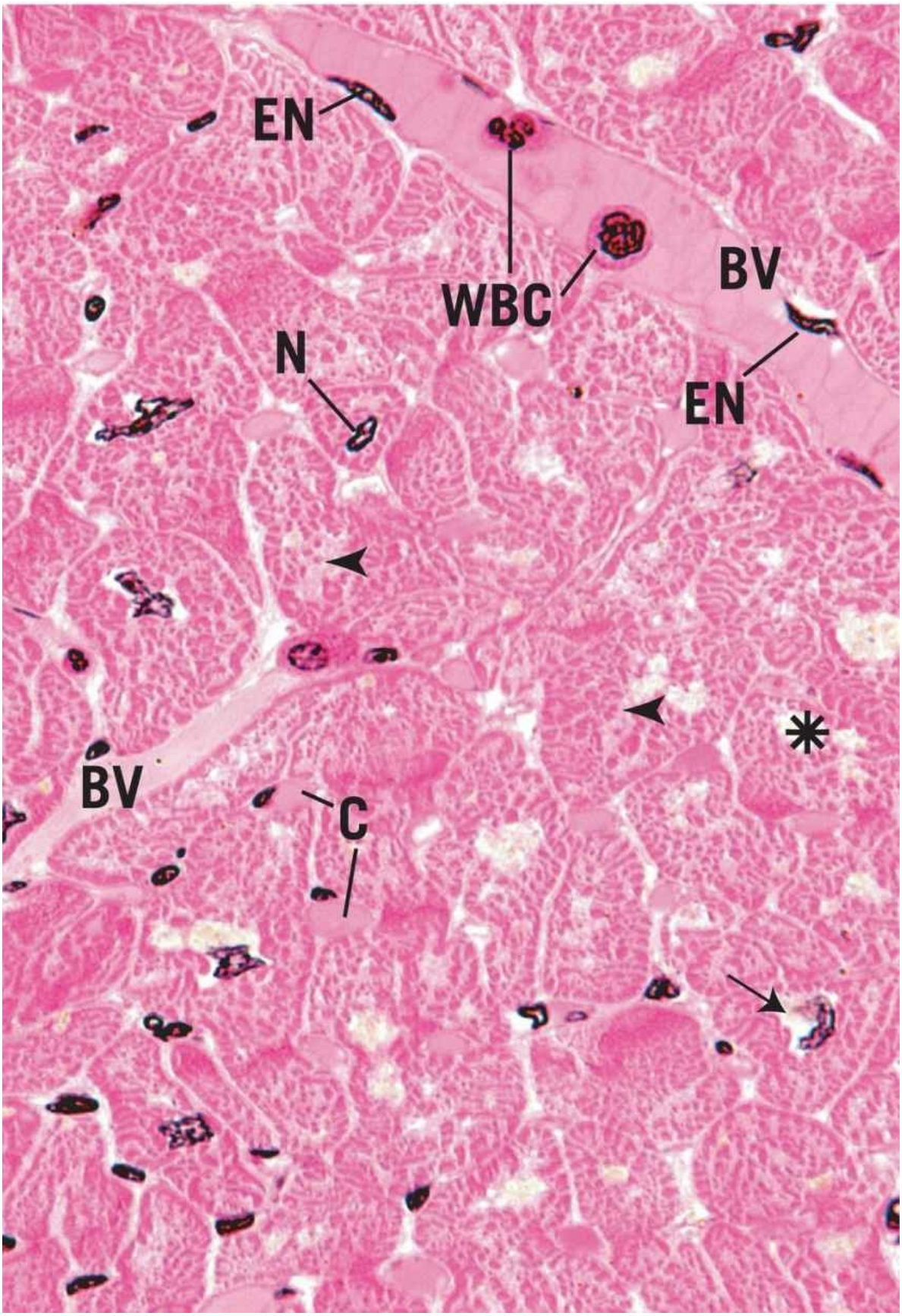
EN
WBC
BV
N
EN
BV
C

FIGURE 4

PLATE 6-9 Cardiac Muscle, Electron Microscopy

FIGURE 1 Cardiac muscle, l.s. Mouse. Electron microscopy. ×11,700.

The **nucleus** (N) of cardiac muscle cells is located in the center of the cell, as is evident from the location of the **sarcolemma** (Sl) in the upper part of the photomicrograph. The sarcoplasm is well endowed with **mitochondria** (m) and **glycogen** (Gl) deposits. Since this muscle cell is contracted, the I bands are not visible. However, the **Z discs** (**Z**) are clearly evident, as are the individual **myofibrils** (M). *Inset*. **Cardiac muscle. l.s. Mouse. Electron microscopy.** ×20,700. An intercalated disc is presented in this electron micrograph. Note that this intercellular junction has two zones, the transverse portion (*asterisk*), composed mostly of desmosome-like junctions, and a longitudinal portion that displays extensive gap junctions (*arrows*).

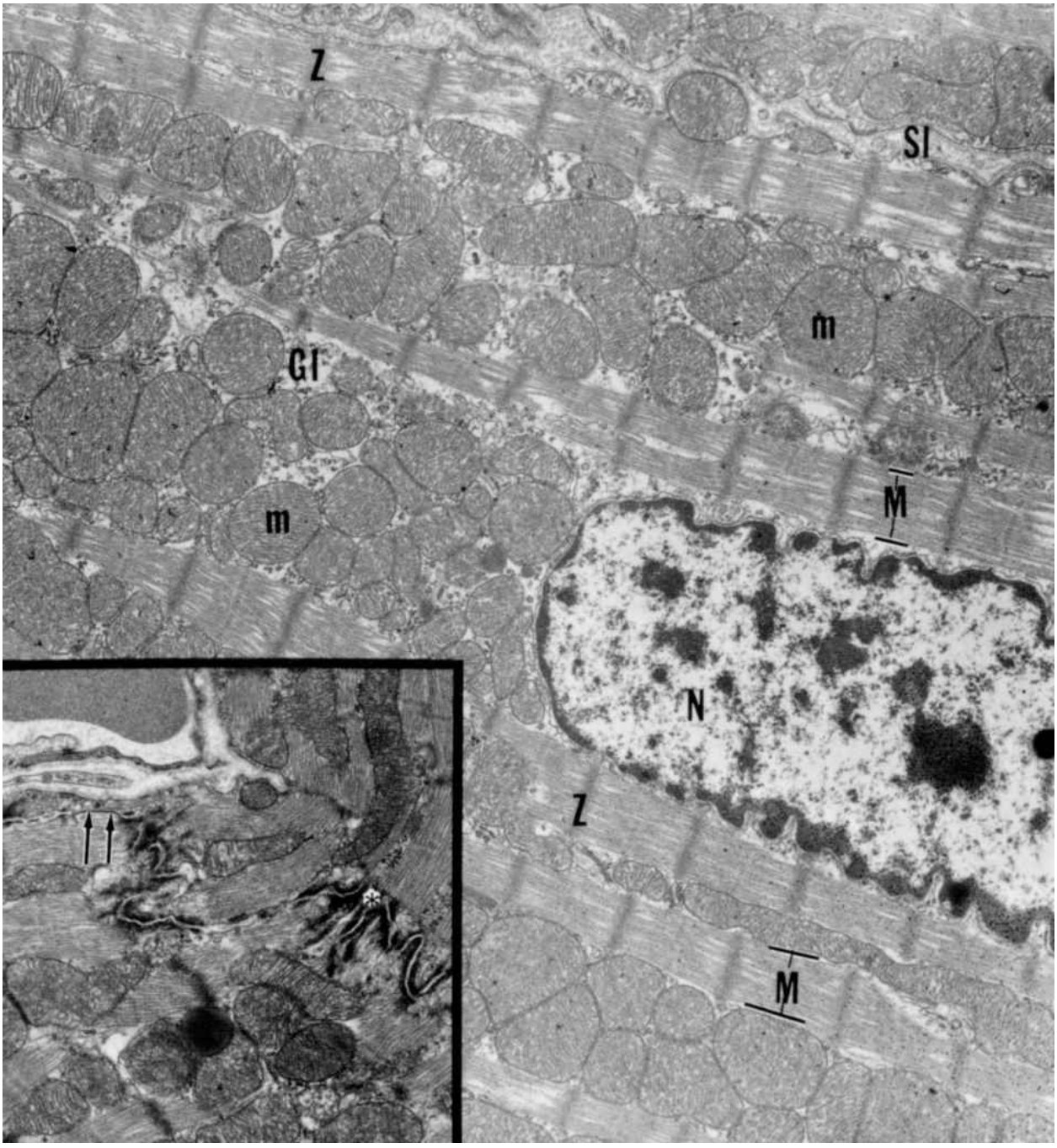

FIGURE 1

Selected Review of Histologic Images

REVIEW PLATE 6-1

FIGURE 1 Skeletal muscle. l.s. Human. Paraffin section. ×270.

This longitudinal section of skeletal muscle fibers demonstrates that the fibers are cylindrical in shape and their **nuclei** (N) are located peripherally just underneath the cell membrane. Each skeletal muscle cell is enveloped by an endomysium, and the **nuclei of the cells of the endomysium** (NEn) are outside the skeletal muscle fibers. The **dark bands** (A) and **light bands** (I) of the sarcomere are just about visible.

FIGURE 2 Skeletal muscle. l.s. Human. Paraffin section. ×540.

This is a higher magnification of the labeled area of the previous figure. Note that the **nucleus** (N) of the skeletal muscle cell is clearly deep to the sarcolemma, whereas the **nucleus of the cells of the endomysium** (NEn) is clearly outside the sarcolemma. The **A bands** (A) and **I bands** (I) are clearly distinguishable from each other.

FIGURE 3 Skeletal muscle. x.s. Human. Paraffin section. ×270.

This transverse section of **skeletal muscle fibers** (F) demonstrates that the cells are cylindrical in shape and their **nuclei** (N) are located peripherally just underneath the sarcolemma. In addition to the endomysium that envelops each muscle fiber, bundles of skeletal muscle fibers are surrounded by a thicker connective tissue element, known as the **perimysium** (P).

FIGURE 4 Skeletal muscle. x.s. Human. Paraffin section. ×540.

This transverse section of **skeletal muscle fibers** (F) is a higher magnification of the previous figure. Observe that the **endomysium** (En) is very slender, whereas the **perimysium** (P) is more substantial. Observe that the skeletal muscle **nuclei** (N) are clearly evident, and note that **capillary profiles** (*arrows*) abound in

skeletal muscle.

KEY			
A	dark band	**N**	nucleus
En	endomysium	**NEn**	nucleus of the cells of the endomysium
F	skeletal muscle fiber		
I	light band	**P**	perimysium

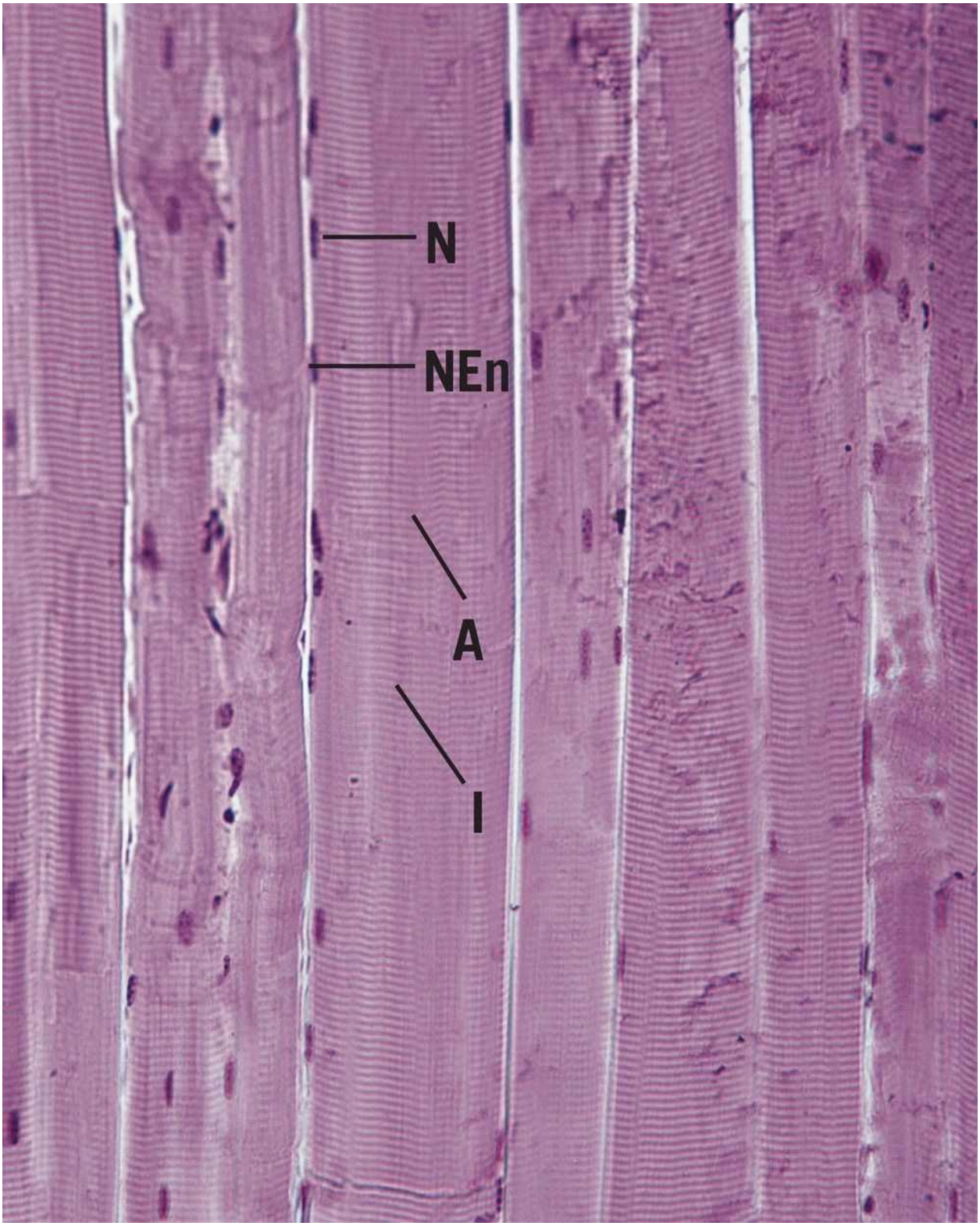

FIGURE 1

FIGURE 2

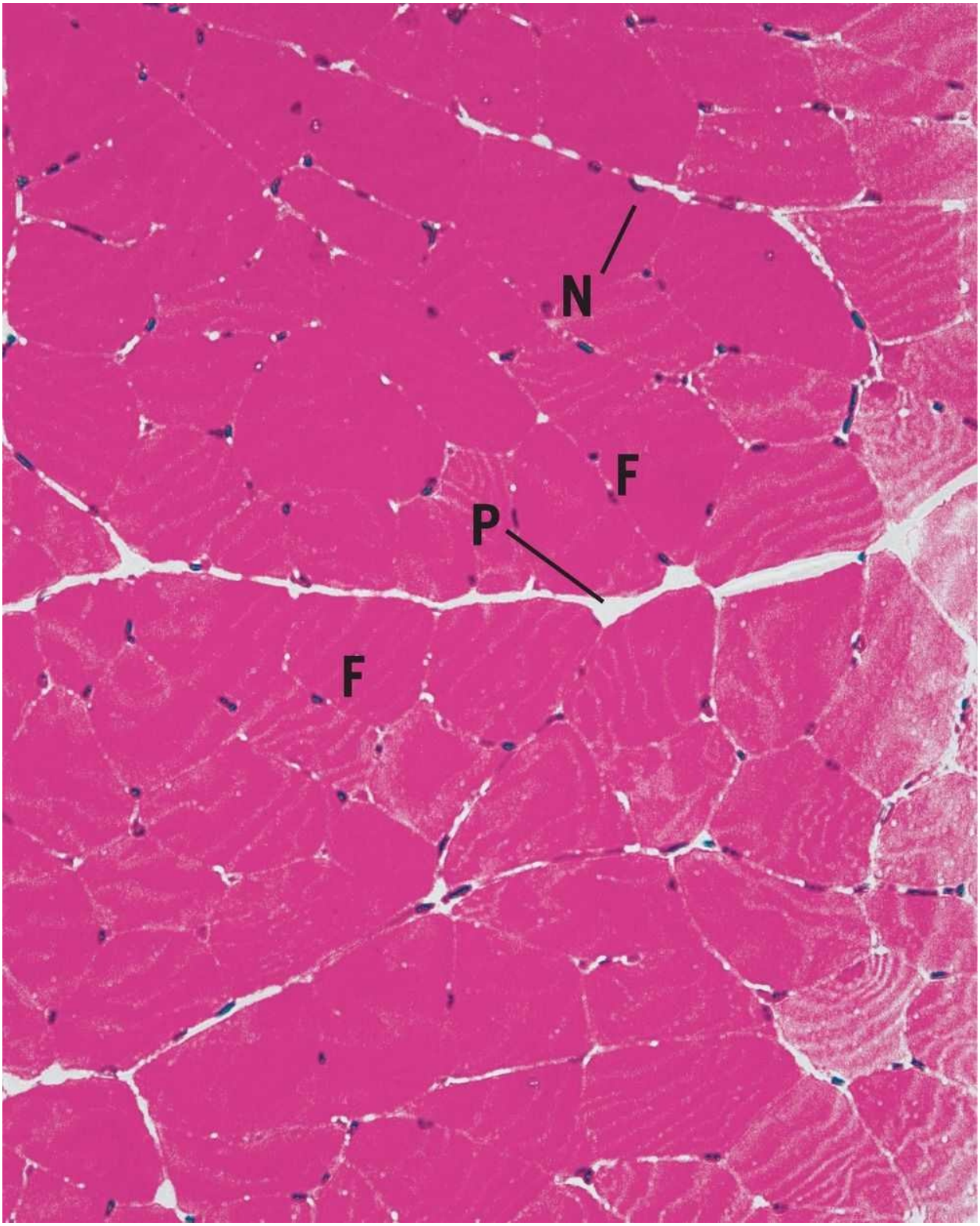

FIGURE 3

FIGURE 4

REVIEW PLATE 6-2

FIGURE 1 Smooth muscle. l.s. Human. Paraffin section. ×270.

This longitudinal section of smooth muscle from the human duodenum exhibits that the spindle-shaped **smooth muscle cells** (sM) are arranged so that they mostly obliterate the spaces between the cells. The **nuclei** (N) of smooth muscle cells are also spindle shaped and are located in the center of the longitudinal extent of the muscle fiber but pressed to the periphery of the cell. **Connective tissue elements** (CT) subdivide the entire muscle into bundles of muscle cells.

FIGURE 2 Smooth muscle. l.s. Human. Paraffin section. ×540.

This is a higher magnification of the right half of the previous figure providing a better appreciation of the spindle shape of the smooth muscle cells. Observe the elongated **cytoplasm** (Cy) and the centrally placed **nucleus** (N).

FIGURE 3 Smooth muscle. x.s. Human. Paraffin section. ×70.

The muscularis externa of the small intestine is composed of an inner circular and an outer longitudinal layer of smooth muscle with **autonomic plexuses** (AN) positioned between them. A transverse section of the small intestine exhibits the outer longitudinal layer of smooth muscle in cross section. Recalling that smooth muscle cells are spindle shaped and their nuclei, also spindle shaped, are much shorter than the muscle cell, it becomes intuitive that, in a random section, some cells will appear without nuclei, others appear whose **nuclei** (N1) are sectioned at their narrowed tips, whereas other **nuclei** (N2) are sectioned near their center, widest region and appear as large circular profiles.

FIGURE 4 Smooth muscle. x.s. Human. Paraffin section. ×540.

This image is a higher magnification of the previous photomicrograph, demonstrating that some of the **nuclei** are sectioned at their widest region (N3),

other **nuclei** are sectioned at their narrowed tips (N1), whereas still other **nuclei** are sectioned in between these two regions (N4). It is clearly evident that most smooth muscle cells are transected in regions to which the nuclei do not extend (*arrow*).

KEY

AN	autonomic plexus	**N1**	nucleus sectioned at its narrow tip	**N4**	nucleus sectioned between its narrowest and widest regions
CT	connective tissue element	**N2**	nucleus sectioned near its center	**sM**	smooth muscle cell
Cy	cytoplasm	**N3**	nucleus sectioned at its widest region		
N	nucleus				

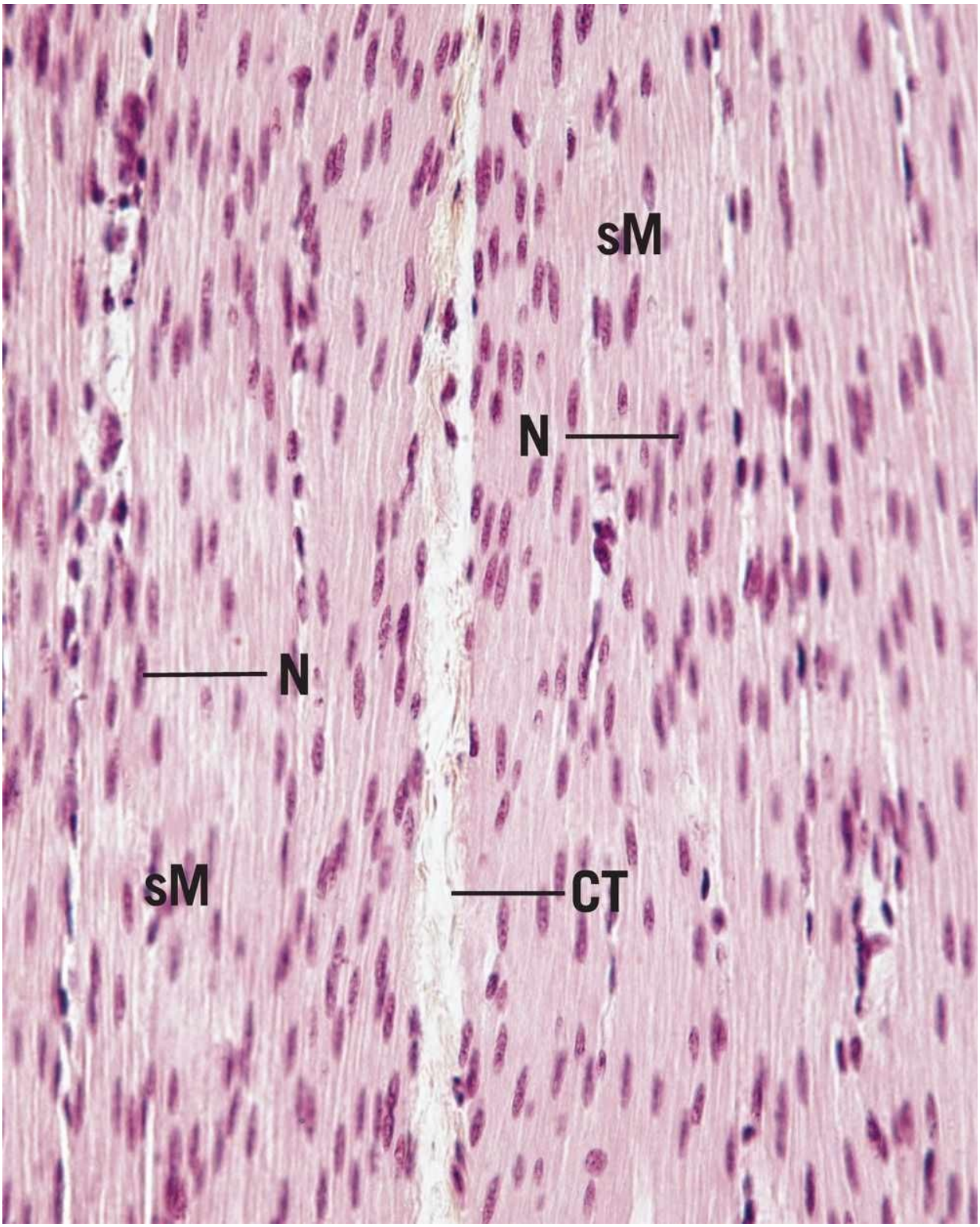

FIGURE 1

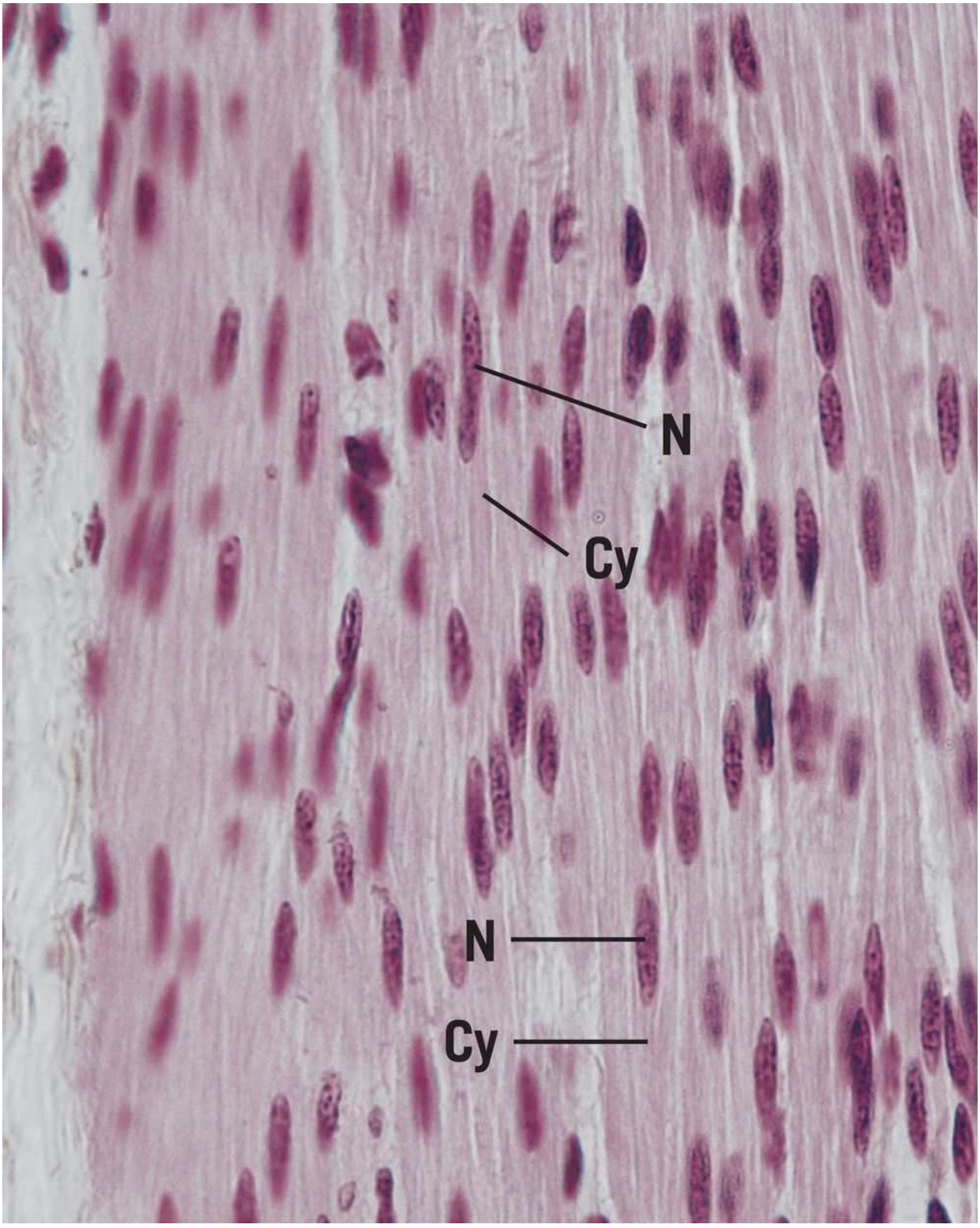

FIGURE 2

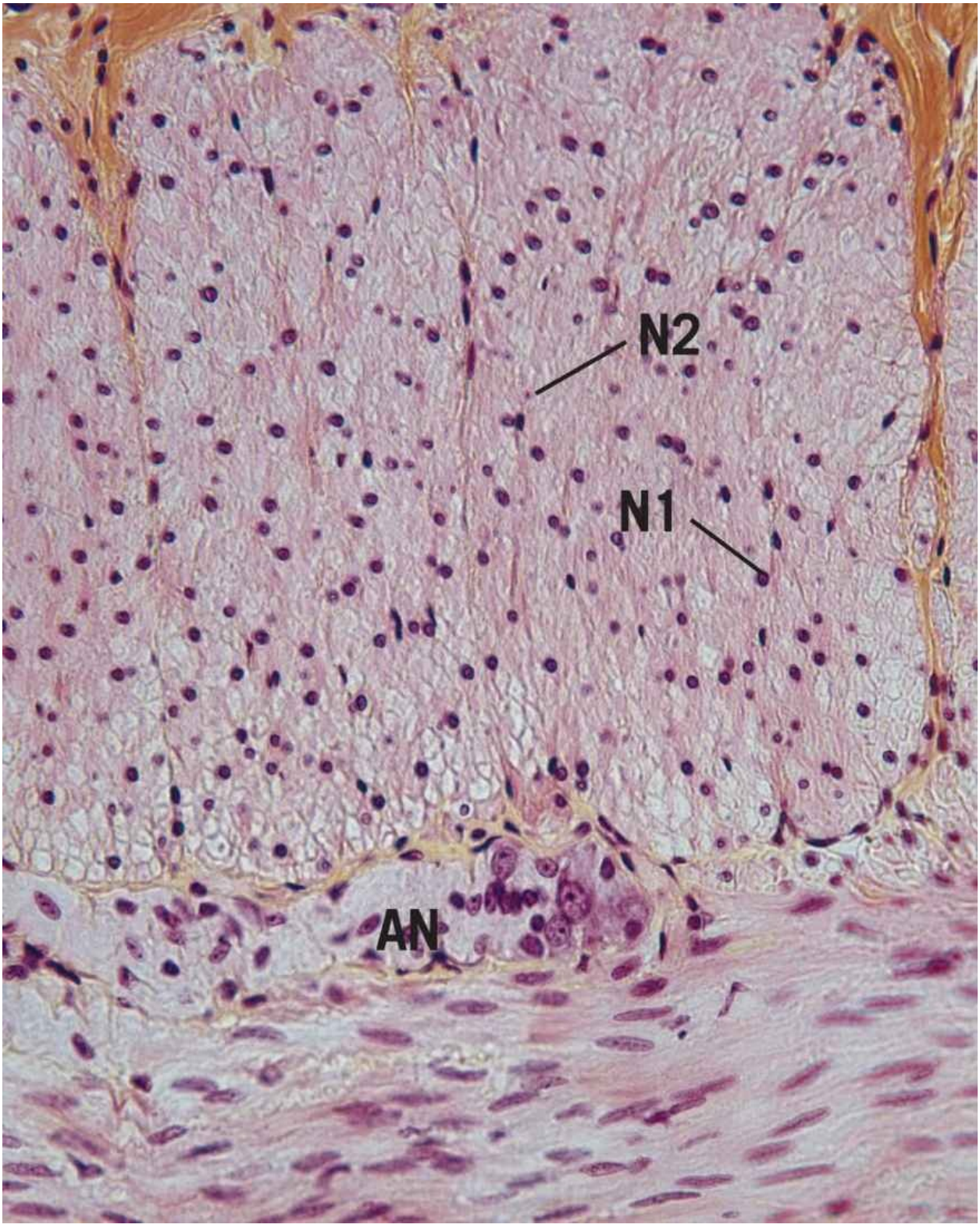

FIGURE 3

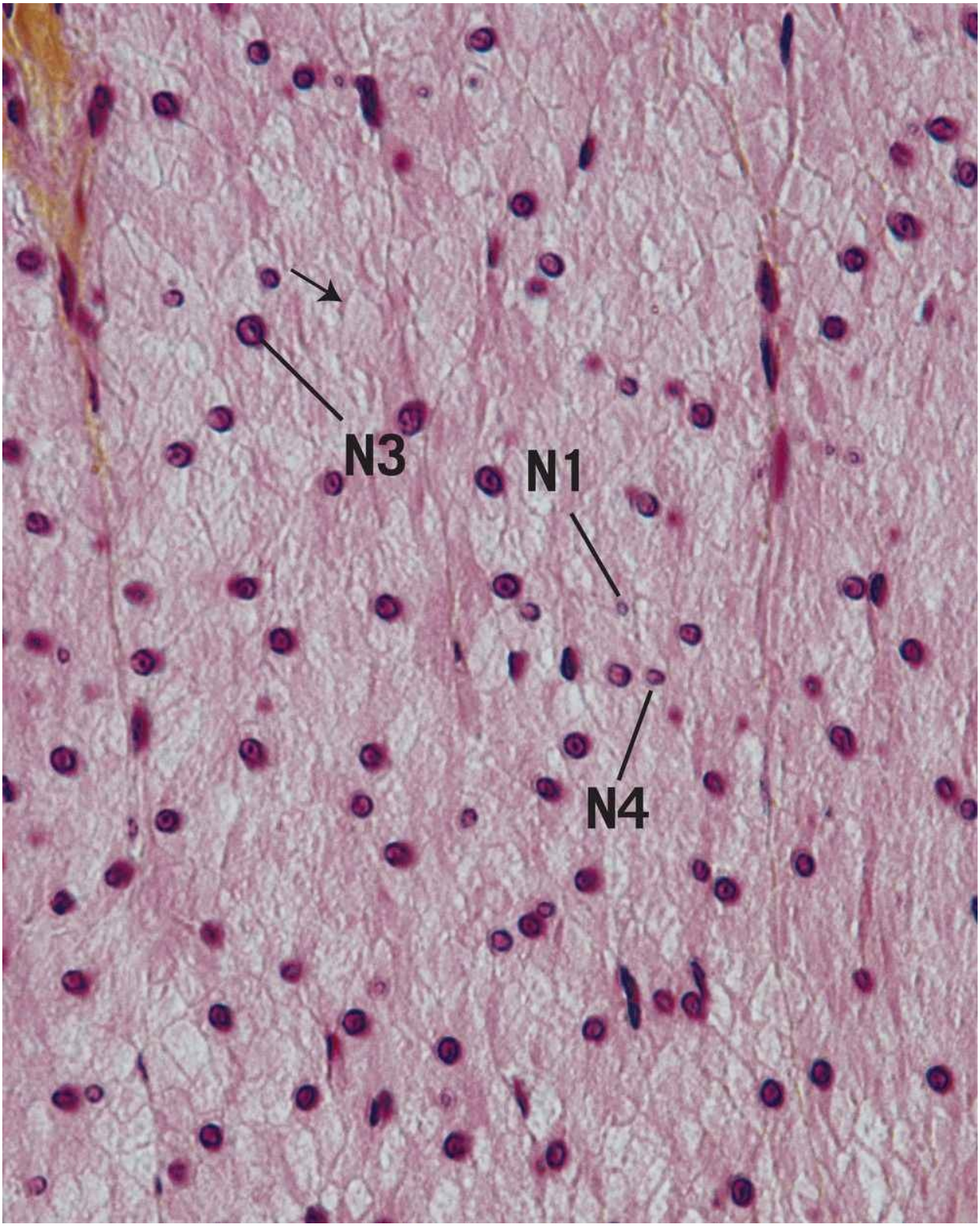

FIGURE 4

REVIEW PLATE 6-3

FIGURE 1 Cardiac muscle. l.s. Human. Paraffin section. ×270.

This longitudinal section of cardiac muscle from the human heart exhibits that the **muscle cells branch** (Br) and that individual cells are separated from one another by specialized intercellular junctions known as **intercalated discs** (*arrows*). Each cardiac muscle cell has a centrally positioned **nucleus** (N).

FIGURE 2 Cardiac muscle. l.s. Human. Paraffin section. ×540.

This image is a higher magnification of the region of the previous photomicrograph where the **branching muscle cell** (Br) is identified. Note the clearly evident **intercalated discs** (*arrows*) as well as the **connective tissue cells** (CTc) located between adjacent cardiac muscle cells.

FIGURE 3 Cardiac muscle. x.s. Human. Paraffin section. ×270.

This transverse section of cardiac muscle from the human heart exhibits that these cells possess a rich **blood supply** (BV). Observe that the **nuclei** (N) of cardiac muscle cells are located at the center of the cell, and, at either end of the nucleus, a clear area of the **sarcoplasm** (Sa) represents a glycogen deposit that was removed during processing.

FIGURE 4 Cardiac muscle. x.s. Human. Paraffin section. ×540.

This transverse section of cardiac muscle is a higher magnification of the previous image. Observe the presence of the centrally positioned **nucleus** (N) in each cell as well as the rich **vascular supply** (BV) of cardiac muscle. The *arrow* points to a region of the cell near either end of the nucleus that, in the live cell, was occupied by a glycogen deposit.

KEY

Br	branching muscle cells	**CTc**	connective tissue cell	**Sa**	sarcoplasm
BV	blood (vascular) supply	**N**	nucleus		

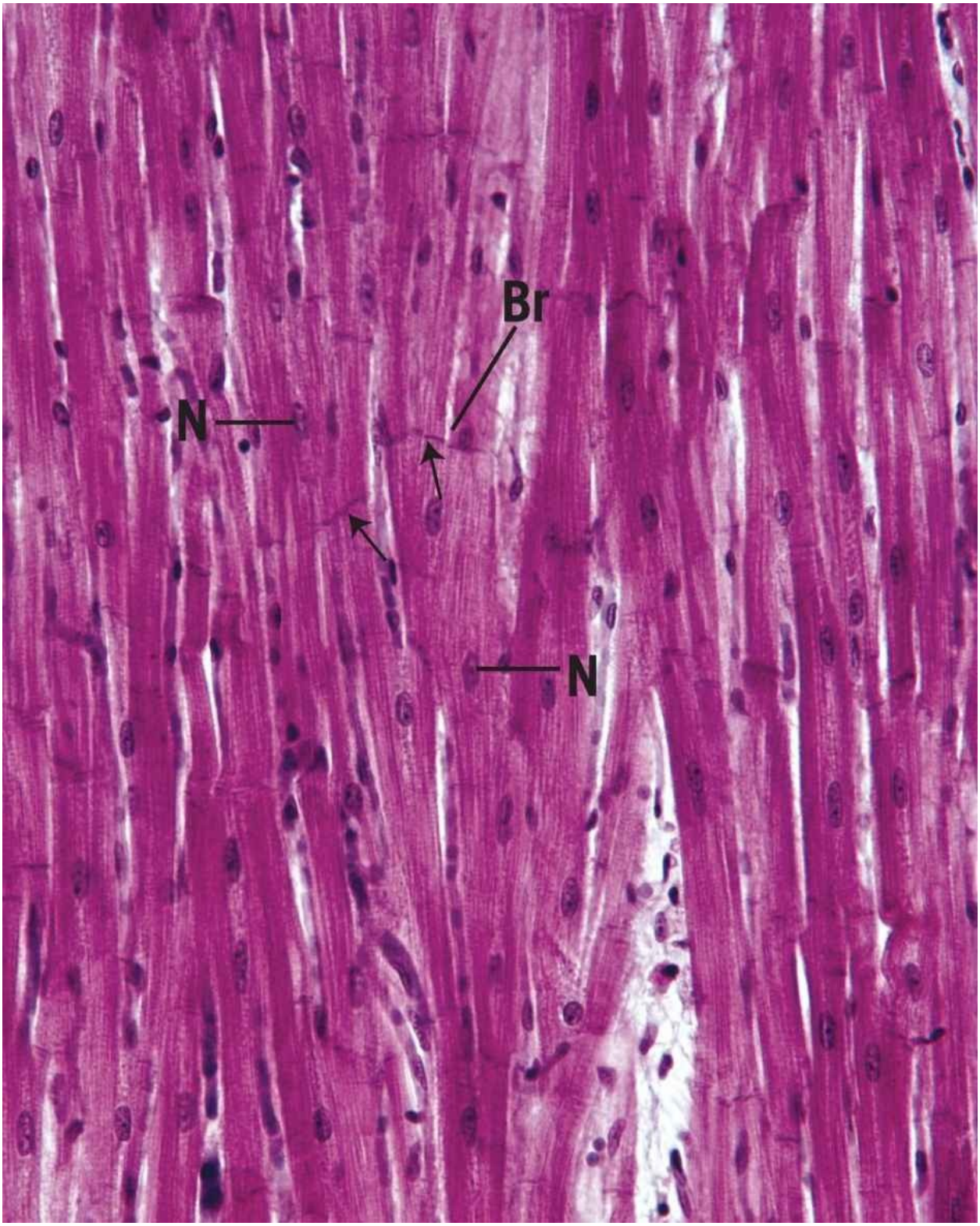

FIGURE 1

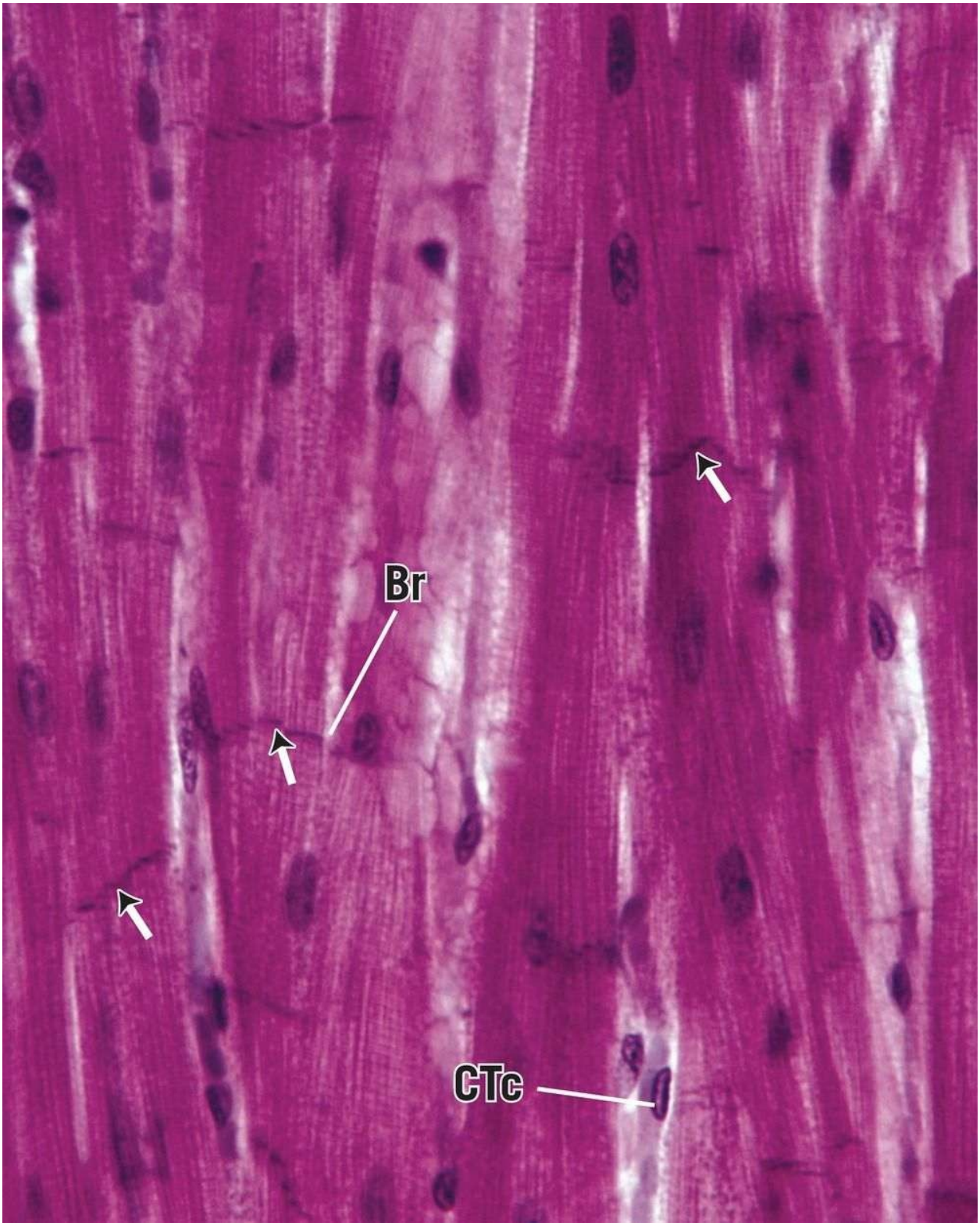

FIGURE 2

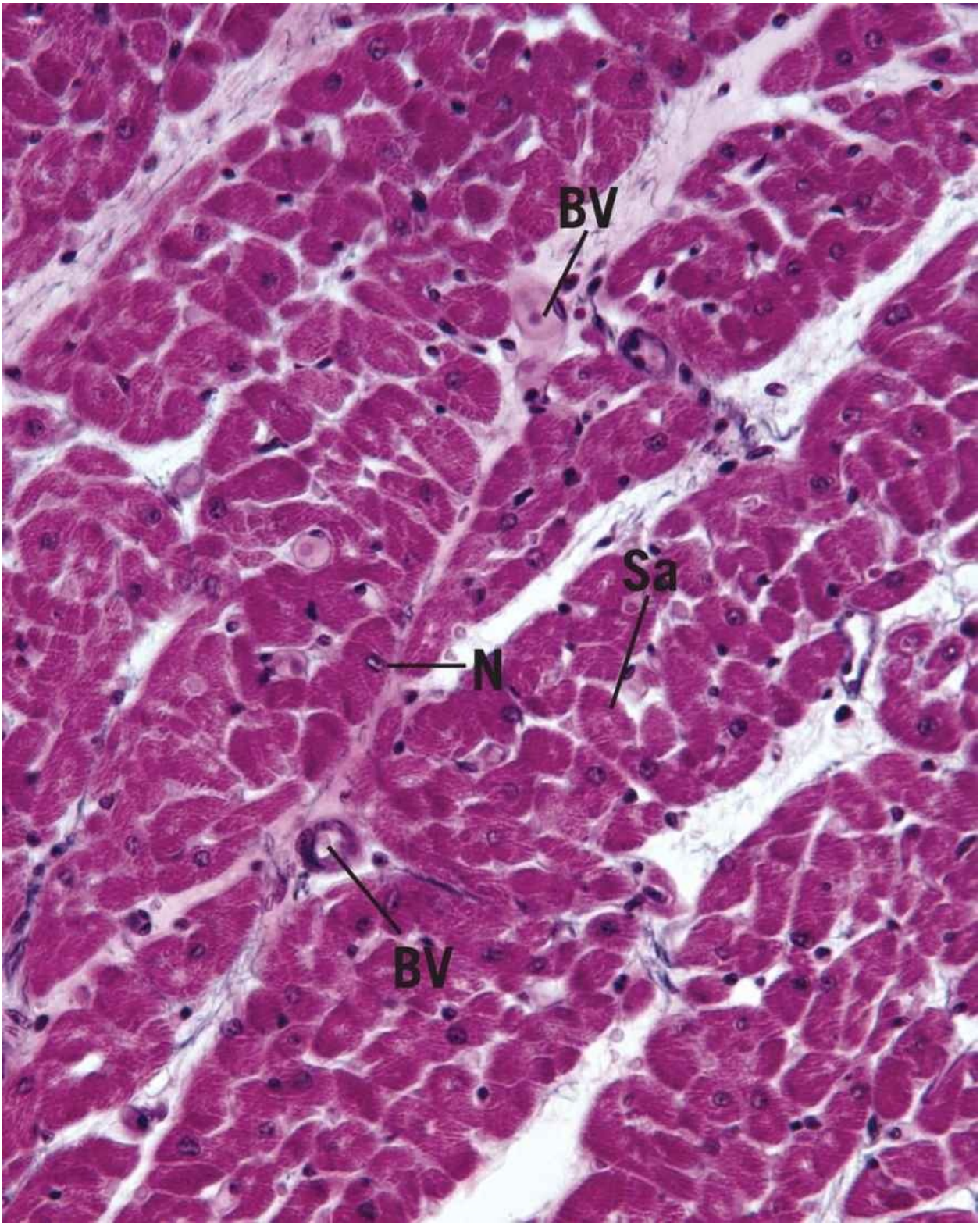

FIGURE 3

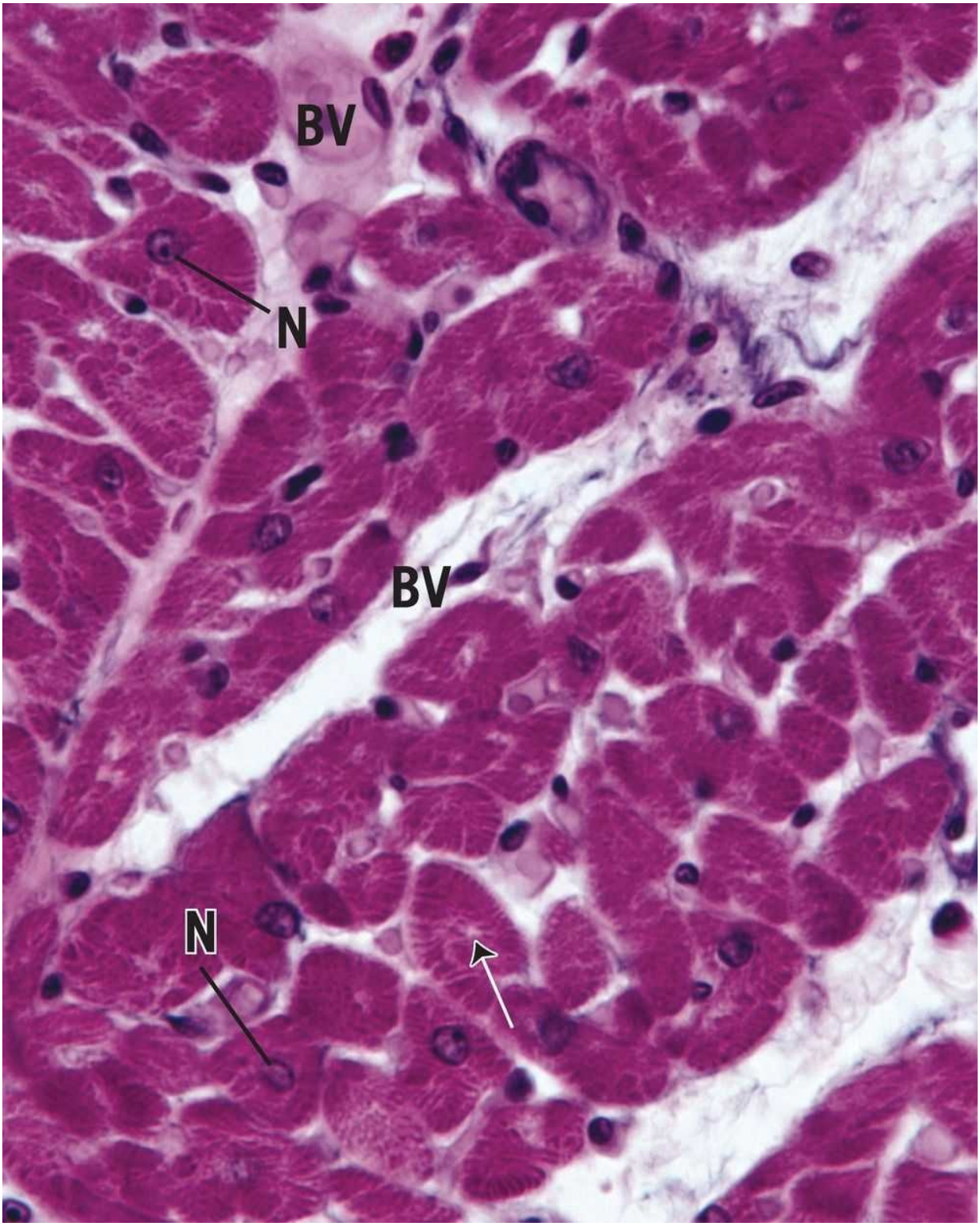

FIGURE 4

Summary of Histologic Organization

I. SKELETAL MUSCLE

A. Longitudinal Section

1. Connective tissue elements

Connective tissue elements of **perimysium** contain nerves, blood vessels, collagen, fibroblasts, and occasionally other cell types. **Endomysium** is composed of fine reticular fibers and basal lamina, neither of which are normally evident with the light microscope.

2. Skeletal muscle cells

Skeletal muscle cells appear as long, parallel, cylindrical fibers of almost uniform diameter. Nuclei are numerous and peripherally located. **Satellite cell** nuclei may be evident. Cross-striations, **A**, **I**, and **Z**, should be clearly noted at higher magnifications, and with oil immersion (or even high dry), the **H zone** and **M disc** may be distinguished in good preparations.

B. Transverse Section

1. Connective tissue elements

Connective tissue elements may be noted, especially **nuclei of fibroblasts**, cross sections of **capillaries**, other small **blood vessels**, and **nerves**.

2. Muscle cells

Muscle cells appear as irregular polygon-shaped sections of fibers of more or less uniform size. **Myofibrils** present a stippled appearance inside the fiber, frequently clustered into distinct but artifactual groups known as Cohnheim's fields. Peripherally, a **nucleus** or two may be noted in many fibers. Fasciculi are closely packed, but the delicate **endomysium** clearly outlines each cell.

II. CARDIAC MUSCLE

A. Longitudinal Section

1. Connective tissue elements

Connective tissue elements are clearly identifiable because of the presence of **nuclei** that are considerably smaller than those of cardiac muscle cells. The connective tissue is rich in vascular components, especially **capillaries**. The **endomysium** is present but indistinct.

2. Cardiac muscle cells

Cardiac muscle cells form long, branching, and anastomosing **muscle fibers**. Bluntly oval **nuclei** are large, are centrally located within the cell, and appear somewhat vesicular. **A** and **I bands** are present but are not as clearly defined as in skeletal muscle. **Intercalated discs**, marking the boundaries of contiguous cardiac muscle cells, may be indistinct unless special staining techniques are used. **Purkinje fibers** are occasionally evident.

B. Transverse Section

1. Connective tissue elements

Connective tissue elements separating muscle fibers from each other are obvious, since **nuclei** of these cells are much smaller than those of cardiac muscle cells.

2. Muscle fibers

Cross-sectional profiles of **muscle fibers** are irregularly shaped and vary in size. **Nuclei** are infrequent but are large and located in the center of the cell. **Myofibrils** are clumped as Cohnheim's fields (an artifact of fixation) in a radial arrangement. Occasionally, **Purkinje fibers** are noted, but they are present only in the subendocardium of the ventricles.

III. SMOOTH MUSCLE

A. Longitudinal Section

1. Connective tissue elements

Connective tissue elements between individual muscle fibers are scant and consist of fine **reticular fibers**. Larger bundles or sheets of muscle fibers are separated by loose connective tissue housing blood vessels and nerves.

2. Smooth muscle cells

Smooth muscle cells are tightly packed, staggered, fusiform structures whose centrally located nuclei are oblong in shape. When the muscle fibers contract, their nuclei assume a characteristic corkscrew shape.

B. Transverse Section

1. Connective tissue elements

A very limited amount of connective tissue, mostly **reticular fibers**, may be noted in the intercellular spaces. Sheets and bundles of smooth muscle are separated from each other by loose connective tissue in which neurovascular elements are evident.

2. Smooth muscle cells

Since **smooth muscle cells** are tightly packed, staggered, fusiform structures, transverse sections produce circular, homogeneous-appearing profiles of various diameters. Only the widest profiles contain **nuclei**; therefore, in transverse section, only a limited number of nuclei will be present.

CHAPTER 7

NERVOUS TISSUE

CHAPTER OUTLINE

GRAPHICS

Graphic 7-1	Spinal Nerve Morphology p. 182
Graphic 7-2	Neurons and Myoneural Junctions p. 183

TABLES

Table 7-1	Nerve Fiber Classification and Conduction Velocities p. 177
Table 7-2	An Alphabetical List of the Most Common Neurotransmitters and Their Function p. 179

PLATES

Plate 7-1	Spinal Cord p. 184
Figure 1	Spinal cord. Silver stain x.s.
Figure 2	Spinal cord. Human, white and gray matter xs.
Figure 3	Spinal cord. Human, ventral horn xs.
Plate 7-2	Cerebellum, Synapse, Electron Microscopy (EM) p. 186
Figure 1	Cerebellum. Human.
Figure 2	Cerebellum. Human.
Figure 3	Purkinje cell. Human, cerebellum.
Figure 4	Synapse, afferent terminals (EM).
Plate 7-3	Cerebrum, Neuroglial Cells p. 188
Figure 1	Cerebrum. Human.
Figure 2	Cerebrum. Human.
Figure 3	Astrocytes, silver stain.
Figure 4	Microglia, silver stain.
Plate 7-4	Sympathetic Ganglia, Sensory Ganglia p. 190
Figure 1	Sympathetic ganglion l.s.
Figure 2	Sympathetic ganglion l.s.
Figure 3	Sensory ganglion. Human, l.s.
Figure 4	Sensory ganglion. Human, l.s.
Plate 7-5	Peripheral Nerve, Choroid Plexus p. 192
Figure 1a	Peripheral nerve l.s.
Figure 1b	Teased myelinated nerve fiber l.s.
Figure 2	Peripheral nerve l.s.
Figure 3	Peripheral nerve x.s.
Figure 4	Choroid plexus.
Plate 7-6	Peripheral Nerve, Electron Microscopy (EM) p. 194
Figure 1	Peripheral nerve (EM) x.s.
Plate 7-7	Neuron Cell Body, Electron Microscopy (EM) p. 196
Figure 1	Neuron, lateral descending nucleus (EM).
Review Plate 7-1 p. 198	
Figure 1	Spinal cord x.s. White and gray matter. Human. Paraffin section.
Figure 2	Spinal cord x.s. White and gray matter. Human. Paraffin section.
Figure 3	Sympathetic ganglion. Human l.s. Paraffin section.
Figure 4	Sensory ganglion (dorsal root ganglion). Human l.s. Paraffin section.
Review Plate 7-2 p. 200	
Figure 1	Peripheral nerve. Human x.s and l.s. Paraffin section.
Figure 2	Peripheral nerve. Human x.s and l.s. Paraffin section. Silver stain.
Figure 3	Cerebellum. Human. Paraffin section.
Figure 4	Cerebellum. Human. Paraffin section.

More than a trillion **neurons** and perhaps ten times as many supporting

neuroglia constitute the nervous tissue, one of the four basic tissues of the body. The nervous tissue specializes in receiving information from the external and internal milieu. The incoming information is processed, integrated, and compared with stored experiences and/or predetermined (reflex) responses, to select and effect an appropriate reaction.

- The reception of information is the function of the sensory component of the **peripheral nervous system** (**PNS**).
- The processes of integration, analysis, and response are performed by the brain and spinal cord comprising the **central nervous system** (**CNS**) with its gray matter and white matter.
- The transmission of the response to the effector organ is relegated to the motor component whose cell bodies are in the CNS but whose long processes form an integral part of the PNS.

Therefore, it should be appreciated that the PNS is merely a physical extension of the CNS, and the separation of the two should not imply a strict dichotomy.

The nervous system may also be divided functionally into somatic and autonomic nervous systems. The **somatic nervous system** exercises conscious control over voluntary functions, whereas the **autonomic nervous system** controls involuntary functions. The autonomic nervous system is a motor system, acting on smooth muscle, cardiac muscle, and some glands. Its three components, **sympathetic**, **parasympathetic**, and **enteric nervous systems**, usually act in concert to maintain homeostasis.

- The sympathetic nervous system prepares the body for action as in a “fight or flight or freeze” mode.
- The parasympathetic system functions to calm the body and provides secretomotor innervation to most exocrine glands.
- The enteric nervous system is more or less a stand-alone system that is responsible for the process of digestion.
    - It is interesting to note that the enteric nervous system is very large; it has about the same number of neurons as does the spinal cord.
    - The actions of the enteric nervous system are modulated by the sympathetic and parasympathetic components of the autonomic nervous system.

The CNS is protected by a bony housing, consisting of the skull and vertebral column, as well as by the **meninges**, a triple-layered connective tissue sheath.

- The outermost meninx is the thick fibrous **dura mater**.
- Deep to the dura mater is the **arachnoid**, a nonvascular connective tissue membrane.
- The innermost vascular **pia mater** is the most intimate investment of the CNS.
- Located between the arachnoid and the pia mater is the **cerebrospinal fluid (CSF)**.

Neurons and Supporting Cells

The structural and functional unit of the nervous system is the **neuron**, a cell that is highly specialized to perform its two major functions of irritability and conductivity. Each neuron is composed of a **cell body (soma, perikaryon)** and processes of varied lengths, known as **axons** and **dendrites**, usually located on opposite sides of the cell body (see Graphic 7-2). A neuron possesses only a single axon. However, depending on the number of dendrites a neuron possesses, it may be

- **unipolar** (a single process but no dendrites—rare in vertebrates, but see below),
- **bipolar** (an axon and one dendrite), or
- the more common **multipolar** (an axon and several dendrites).

An additional category exists where the single dendrite and the axon fuse during embryonic development, giving the false appearance of a unipolar neuron; therefore, it is known as a **pseudounipolar neuron**, although recently neuroanatomists began to refer to this neuron type as a **unipolar neuron**.

Neurons also may be classified according to their function. **Sensory neurons** receive stimuli from either the internal or external environment and then transmit these impulses toward the CNS for processing. **Interneurons** act as connectors between neurons in a chain or typically between sensory and motor neurons within the CNS. **Motoneurons** conduct impulses from the CNS to the targets cells (muscles, glands, and other neurons).

Information is transferred from one neuron to another across an intercellular space or gap, the **synapse**. Depending on the regions of the neurons participating in the formation of the synapse, it could be axodendritic, axosomatic, axoaxonic, or dendrodendritic.

- Most synapses are axodendritic and involve one of many **neurotransmitter**

substances (such as **acetylcholine**) that is released by the axon of the first neuron into the synaptic cleft.

- The neurotransmitter momentarily destabilizes the plasma membrane of the dendrite, and a wave of depolarization passes along the second neuron, which will cause the release of a neurotransmitter substance at the terminus of its axon.
    - This type of a chemical synapse is an **excitatory synapse**, which results in the transmission of an impulse.
    - Another type of synapse may stop the transmission of an impulse by stabilizing the plasma membrane of the second neuron; it is called an **inhibitory synapse**.

Neuroglial cells function in the metabolism and the support of neurons. To prevent spontaneous or accidental depolarization of the neuron's cell membrane, specialized neuroglial cells provide a physical covering over its entire surface. In the CNS, these cells are known as **astrocytes** and **oligodendroglia**, whereas in the PNS, they are **capsule** and **Schwann cells**.

- Oligodendroglia and Schwann cells have the capability of forming **myelin sheaths** around axons (Graphic 7-2), which increases the conduction velocity of the impulse along the axon. The region where the myelin sheath of one Schwann cell (or oligodendroglion) ends and the next one begins is referred to as the **node of Ranvier**.
- Additionally, the CNS possesses **microglia**, which are **macrophages** derived from monocytes, and **ependymal cells**, which line brain ventricles and the central canal of the spinal cord.

Certain terms must be defined to facilitate understanding of the nervous system. A **ganglion** is a collection of nerve cell bodies in the PNS, whereas a similar collection of soma in the CNS is called a **nucleus**. A bundle of axons traveling together in the CNS is known as a **tract (**or **fasciculus** or **column)**, whereas a similar bundle in the PNS is known as a **peripheral nerve** (nerve).

Peripheral Nerves

- **Peripheral nerves** are composed of numerous nerve fibers, some myelinated and some nonmyelinated (Table 7-1) collected into several fascicles (bundles). These bundles possess a thick connective tissue sheath, the **epineurium** (see Graphic 7-1).

- Each fascicle within the epineurium is surrounded by a **perineurium** consisting of an outer connective tissue layer and an inner layer of flattened epithelioid cells.
- Each nerve fiber and associated Schwann cell has its own slender connective tissue sheath, the **endoneurium**, whose components include fibroblasts, an occasional macrophage, and collagenous and reticular fibers.

Table 7-1 Nerve Fiber Classification and Conduction Velocities

Fiber Group	Diameter (μm)	Conduction Velocity (m/s)	Function
A fibers Thick myelin sheath	1–20	15–120	Motor: skeletal muscles Sensory: pain, touch, temperature, proprioception
B fibers Thin myelin sheath	1–3	3–15	Mostly visceral afferents; preganglionic autonomic fibers; pain fibers; pressure sensation
C fibers Nonmyelinated	0.5–1.5	0.5–2	Chronic pain fibers and postganglionic autonomic fibers

Histophysiology

I. MEMBRANE RESTING POTENTIAL

The normal concentration of $\mathbf{K^+}$ is about 20 times greater inside the cell than outside, whereas the concentration of $\mathbf{Na^+}$ is 10 times greater outside the cell than inside, establishing an electrical charge difference (**potential difference**) across the neuron cell membrane. This difference is maintained by the presence of **potassium leak channels** in the plasmalemma.

- These potassium leak channels are always open, and it is through these channels that K^+ ions diffuse from inside the cell to the outside, thus establishing a **positive charge on the outer** aspect and a **negative (less positive) charge on the internal** aspect of the cell membrane, with a steady potential difference, known as the **resting potential**, of approximately −70 mV.
- It should be noted that Na^+ ions can also traverse this channel, but at a hundredfold slower rate than potassium ions.

- Although the majority of the establishment of the resting membrane potential is due to the potassium leak channels, the action of the **Na^+-K^+ pumps** of the cell membrane also make a minor contribution.

II. ACTION POTENTIAL

The **action potential** is an electrical activity where charges move along the membrane surface. It is an **all-or-none response** whose duration and amplitude are constant. Some axons are capable of sustaining up to 1,000 impulses/sec.

- **Generation of an action potential** begins when a region of the plasma membrane is **depolarized**.
- As the resting potential diminishes, a **threshold level** is reached, voltage-gated Na^+ channels open, Na^+ rushes into the cell, and at that point the **resting potential is reversed**, so that the inside becomes positive with respect to the outside.
- In response to this reversal of the resting potential, the voltage-gated Na^+ channel closes and for the next 1 to 2 msec cannot be opened (the **refractory period**).
- The reason why these voltage-gated Na^+ channels cannot be opened immediately is because they have two gates, one on the extracellular opening, known as the **activation gate**, and the other on the intracellular opening, known as the **inactivation gate**, and both must be open for Na^+ ions to traverse it. The activation gate opens when the resting potential is disturbed and does not close as long as the cell membrane is depolarized. The inactivation gate also opens upon membrane depolarization; however, it closes within a few ten thousand of a second after opening and remains closed for about 2 msec, impeding the further movement of Na^+ ions across the Na^+ channel.
- Depolarization also causes the **opening** of voltage-gated K^+ channels (*note that these are different from the potassium leak channels*) through which potassium ions exit the cell, thus repolarizing the membrane and ending not only the refractory period of the Na^+ channel but also causing the closure of the voltage-gated potassium channel.

The movement of Na^+ ions that enter the cell causes depolarization of the cell membrane toward the axon terminal **(orthodromic spread)**. Although

sodium ions also move away from the axon terminal **(antidromic spread)**, they are unable to affect sodium channels in the antidromic direction, since those channels are in their refractory period.

III. MYONEURAL JUNCTION

Neurons also communicate with other effector cells at synapses. A special type of synapse, between skeletal muscle cells and neurons, is known as a **myoneural junction**. The axon forms a terminal swelling, known as the **axon terminal** (**end-foot**) that comes close to but does not contact the muscle cell's sarcolemma.

- Mitochondria, synaptic vesicles, and elements of smooth endoplasmic reticulum are present in the axon terminal.
- The axolemma involved in the formation of the synapse is known as the **presynaptic membrane**, whereas
- the sarcolemmal counterpart is known as the **postsynaptic membrane**.
    - The presynaptic membrane has **sodium channels**, **voltage-gated calcium channels**, and **carrier proteins** for the cotransport of Na^+ and choline.
    - The postsynaptic membrane has **acetylcholine receptors**, as well as slight invaginations known as **junctional folds**.
    - A basal lamina containing the enzyme **acetylcholinesterase** is also associated with the postsynaptic membrane.
- As the impulse reaches the end-foot, sodium channels open, and the presynaptic membrane becomes depolarized, resulting in the opening of the voltage-gated calcium channels and the influx of Ca^+ into the end-foot.
- The high intracellular calcium concentration causes the synaptic vesicles, containing **acetylcholine**, proteoglycans, and ATP, to fuse with the presynaptic membrane and release their contents into the synaptic cleft.
- The process of fusion depends on receptor molecules in both vesicles and the presynaptic membranes.
    - These receptor molecules are known as **vesicular docking proteins** and **presynaptic membrane docking proteins**.
- After the contents of the synaptic vesicle is released, the presynaptic

membrane is larger than prior to fusion, and this excess membrane will be recycled via the formation of clathrin-coated vesicles, thus maintaining the morphology and requisite surface area of the presynaptic membrane.

- The released acetylcholine binds to **acetylcholine receptors** of the sarcolemma, thus opening **sodium channels**, resulting in sodium influx into the muscle cell, depolarization of the postsynaptic membrane, and the subsequent generation of an action potential and muscle cell contraction.
- **Acetylcholinesterase** of the basal lamina cleaves acetylcholine into **choline** and acetate, ensuring that a single release of the neurotransmitter substance will not continue to generate excess action potentials.
    - The choline is returned to the end-foot via carrier proteins that are powered by a sodium gradient, where it is combined with activated acetate (derived from mitochondria), a reaction catalyzed by **acetylcholine transferase**, to form acetylcholine.
    - The newly formed acetylcholine is transported into forming synaptic vesicles by a proton pump–driven, antiport carrier protein.

IV. NEUROTRANSMITTERS AND NEUROMODULATORS

Signaling molecules released by neurons form two major categories: **neurotransmitters** that act *directly* on ion channels (and are **primary messengers**) and **neuromodulators** (neurohormones) that act *indirectly* on ion channels by utilizing **second messenger systems** (via G protein or receptor kinase intermediaries). Although both evoke the requisite response, neurotransmitters act faster but produce a short response (usually in millisecond durations), whereas neuromodulators act slower but produce a long response (some lasting a few minutes). Although there are at least 100 neurotransmitters and neuromodulators, they are classified into four categories:

- small molecule transmitters (mostly *neurotransmitters*),
- neuropeptides (mostly *neuromodulators*),
- gases (mostly *neuromodulators*), and
- miscellaneous (mostly *neurotransmitters*).

A list of the most common neurotransmitters are presented in Table 7-2.

Table 7-2 An Alphabetical List of the Most Common Neurotransmitters and Their Function

Neurotransmitter	Major Function	Location in Nervous System	Additional Information
Acetylcholine	Excitatory/ inhibitory	Myoneural junction; autonomic nervous system; striatum	Removed by the enzyme acetylcholinesterase; cholinergic neurons degenerate in Alzheimer's disease
Adenosine triphosphate (ATP)	Excitatory	Motorneurons of the spinal cord; autonomic ganglia	Also coreleased with numerous neurotransmitters
β-Endorphin	Inhibitory	Hypothalamus; nucleus solitarius	Least numerous of the opioid neurotransmitter-containing cells; function in pain suppression
Dopamine	Excitatory	Neurons of the substantia nigra, arcuate nucleus, and tegmentum	Associated with Parkinson's disease; inhibition of prolactin release; schizophrenia
Dynorphin	Inhibitory	Hypothalamus; amygdala; limbic system	More numerous than β-endorphin–containing cells; function in pain suppression
Enkephalins	Inhibitory	Raphe nuclei; striatum; limbic system; cerebral cortex	More numerous than β-endorphin–containing cells; function in pain suppression
Epinephrine	Excitatory	Rostral medulla	Not commonly present in the CNS
γ-Aminobutyric acid (GABA)	Inhibitory	Mostly local circuit interneurons	Decreased GABA synthesis in vitamin B_6 deficiency
Glutamate	Excitatory	Most excitatory neurons of the CNS	Glutamate–glutamine cycle; excitotoxicity
Glycine	Inhibitory	Neurons of the spinal cord	Activity blocked by strychnine
Nitric oxide (NO)	Inhibitory	Cerebellum; hippocampus; olfactory bulb	Smooth muscle relaxant, thus strong vasodilator
Norepinephrine (noradrenaline)	Excitatory	Postganglionic sympathetic neurons; locus ceruleus	Associated with mood and mood disorders (mania, depression, anxiety, and panic)
Serotonin (5-hydroxytryptamine)	Excitatory	Pineal body; raphe nuclei of midbrain, pons, and medulla	Associated with sleep modulation; arousal, cognitive behaviors
Somatostatin	Inhibitory	Amygdala, small dorsal root ganglion cells, and hypothalamus	Also known as somatotropin release–inhibiting factor
Substance P	Excitatory	Dorsal root and trigeminal ganglia (C and Aδ fibers)	Composed of 11 amino acids; associated with transmission of pain

CNS, central nervous system.

V. BLOOD–BRAIN BARRIER

The selective barrier that exists between the neuronal tissue of the CNS and many blood-borne substances is termed the **blood–brain barrier**. This barrier is formed by the **fasciae occludentes** of contiguous endothelial cells lining the continuous capillaries that course through the neural tissues. Certain substances (i.e., O_2, H_2O, CO_2, and selected small lipid-soluble substances and some drugs) can penetrate the barrier, usually due to the presence of **aquaporins** of the endothelial cell plasma membranes. However, others, including glucose, certain vitamins, amino acids, and drugs, among others, access passage only by **receptor-mediated transport** and/or via active transport-driven **carrier**

proteins. Certain ions are also transported via **active transport**. It is also believed that the basal lamina investing the capillary endothelium, pericytes, and the end-feet of perivascular neuroglia (the **perivascular glia limitans**) may play role in the maintenance of the barrier that regulates the transport of materials between the brain and its vascular supply. The combination of the blood–brain barrier, perivascular glia limitans, and pericytes has been referred to in the recent literature as the **neurovascular unit**, and it is this complex that regulates the movement of molecules between the brain and the central nervous system and the blood vessels that supply it.

CLINICAL CONSIDERATIONS

Neuroglial Tumors

Almost 50% of the intracranial tumors are due to proliferation of neuroglial cells. Some of the neuroglial tumors, such as **oligodendroglioma**, are of mild severity, whereas others, such as **glioblastoma** that are neoplastic cells derived from astrocytes, are highly invasive and usually fatal.

Huntington's Chorea

Huntington's chorea is a hereditary condition that becomes evident in the third and fourth decade of life. Initially, this condition affects only the joints but later is responsible for motor dysfunction and dementia. It is thought to be caused by the loss of neurons of the CNS that produce the neurotransmitter **GABA**. The advent of dementia is thought to be related to the loss of acetylcholine-secreting cells.

Parkinson's Disease

Parkinson's disease is related to the loss of the neurotransmitter **dopamine** in the brain. This crippling disease causes muscular rigidity, tremor, slow movement, and progressively difficult voluntary movement.

Therapeutic Circumvention of the Blood–Brain Barrier

The selective nature of the blood–brain barrier prevents certain therapeutic drugs and neurotransmitters conveyed by the bloodstream from entering the CNS. For example, the perfusion of **mannitol** into the bloodstream changes the capillary permeability by altering the tight junctions, thus permitting administration of therapeutic drugs. Other therapeutic drugs can be attached to

antibodies developed against **transferrin receptors** located on the luminal aspect of the plasma membranes of these endothelial cells that will permit transport into the CNS.

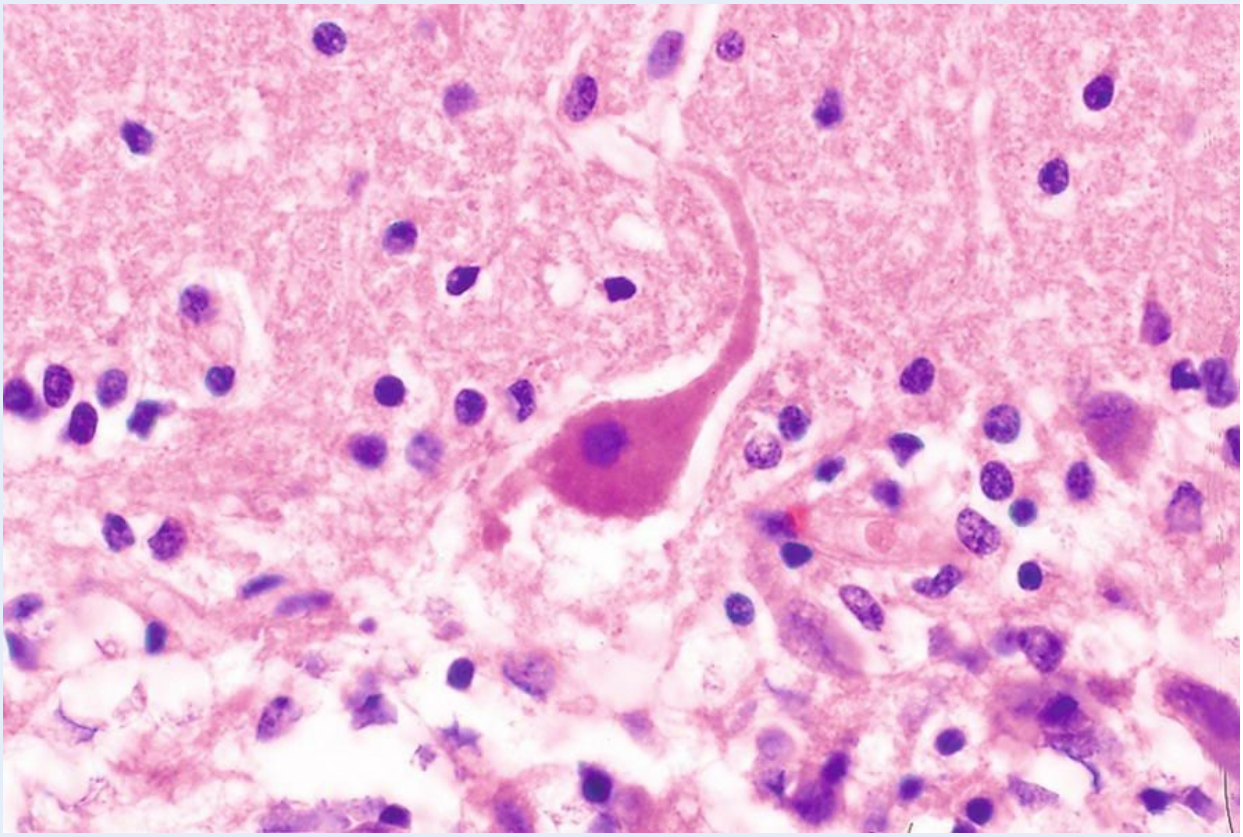

This Purkinje cell from the cerebellum of a patient displays a high degree of eosinophilia and is considered to be a red neuron. The presence of such cells indicates that the patient had an ischemic injury of a region of the cerebellum. Note that the cell is reduced in size, its nucleus is pyknotic, and the nucleolus is not evident. If this cell had died because of an apoptotic event, its cytoplasm would be basophilic. (Reprinted from Mills SE, ed. Histology for Pathologists, 4th ed. Philadelphia, PA: Lippincott Williams & Wilkins, 2012. p. 308, with permission.)

Guillain-Barré Syndrome

Guillain-Barré syndrome is a form of immune-mediated condition resulting in rapidly progressing weakness with possible paralysis of the extremities and, occasionally, even of the respiratory and facial muscles. This demyelinating disease is often associated with a recent respiratory or gastrointestinal infection; the muscle weakness reaches its greatest point within 3 weeks of the

initial symptoms, and 5% of the afflicted individuals die of the disease. Early recognition of the disease is imperative for complete (or nearly complete) recovery.

Ischemic Injury

Ischemia, the reduction of blood supply to an organ, such as the brain, results in hypoxia and subsequent cell death. The cause of ischemia could be blockage of a blood vessel that serves the particular area, or of another vessel farther away whose responsibility is to supply blood flow to the particular vessels in question. Other causes of diminished blood supply could be lowered blood pressure, cardiac insufficiency, accidental injury to a vessel, and a myriad of other factors. Ischemia in the brain is evidenced by the presence of necrotic neurons (different from apoptotic neurons) whose cytoplasm displays a high degree of eosinophilia. These necrotic neurons are known as **red neurons**.

Alzheimer's Disease

Alzheimer's disease (**AD**) is one of the most common forms of dementia that affects approximately five million people in the United States and more than 30 million people globally. This devastating condition begins, on the average, around the age of 65 but may affect individuals at a much younger age. The early onset of AD is often masked as symptoms of stress or “senior moments”; however, it progresses to include the incapacity to remember newly acquired information. Additional symptoms develop as the disease continues its progress, namely, personality changes to a more hostile and petulant behavior accompanied by uncertainty and language difficulty. Moreover, the patient experiences an inability to remember previously known personal and general information, and the patient eventually becomes unable to take care of bodily functions, resulting in immobility and muscle loss. Individuals diagnosed with Alzheimer's disease usually die within 7 to 10 years. Although the cause of the disease is not known, it has been suggested that the intraneuron presence of neurofibrillary tangles, formed by coalescence of modified tau proteins, and the deposition of beta-amyloid–like protein interfere with neuronal function.

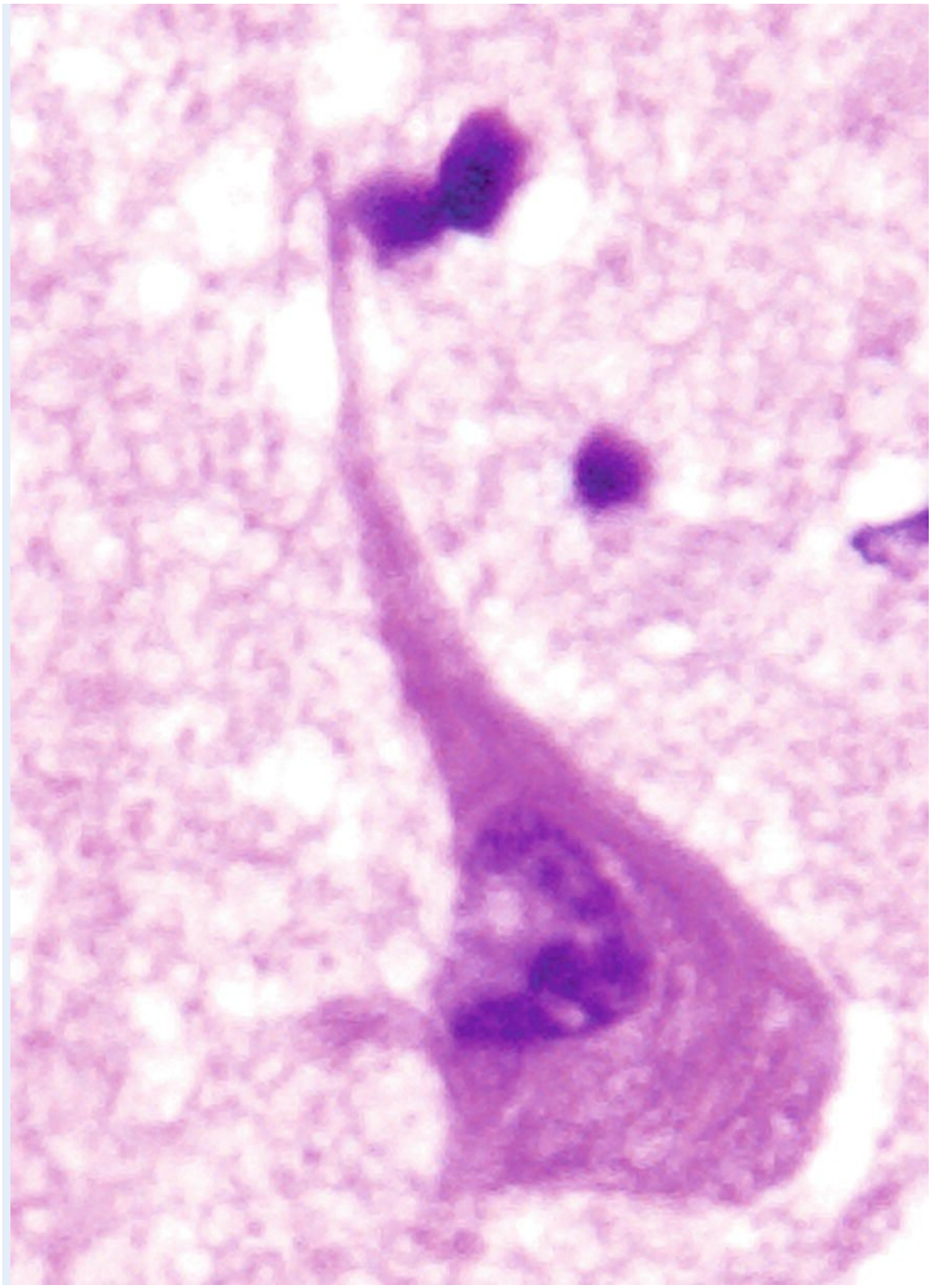

The neuron depicted in this photomicrographs is from a patient who died as a result of Alzheimer's disease. Note the presence of neurofibrillary tangles in its cytoplasm. (Reprinted from Mills SE, et al., eds. Sternberg's Diagnostic Surgical Pathology, 6th ed. Philadelphia, PA: Lippincott Williams & Wilkins, 2015. p. 479, with permission.)

GRAPHIC 7-1 Spinal Nerve Morphology

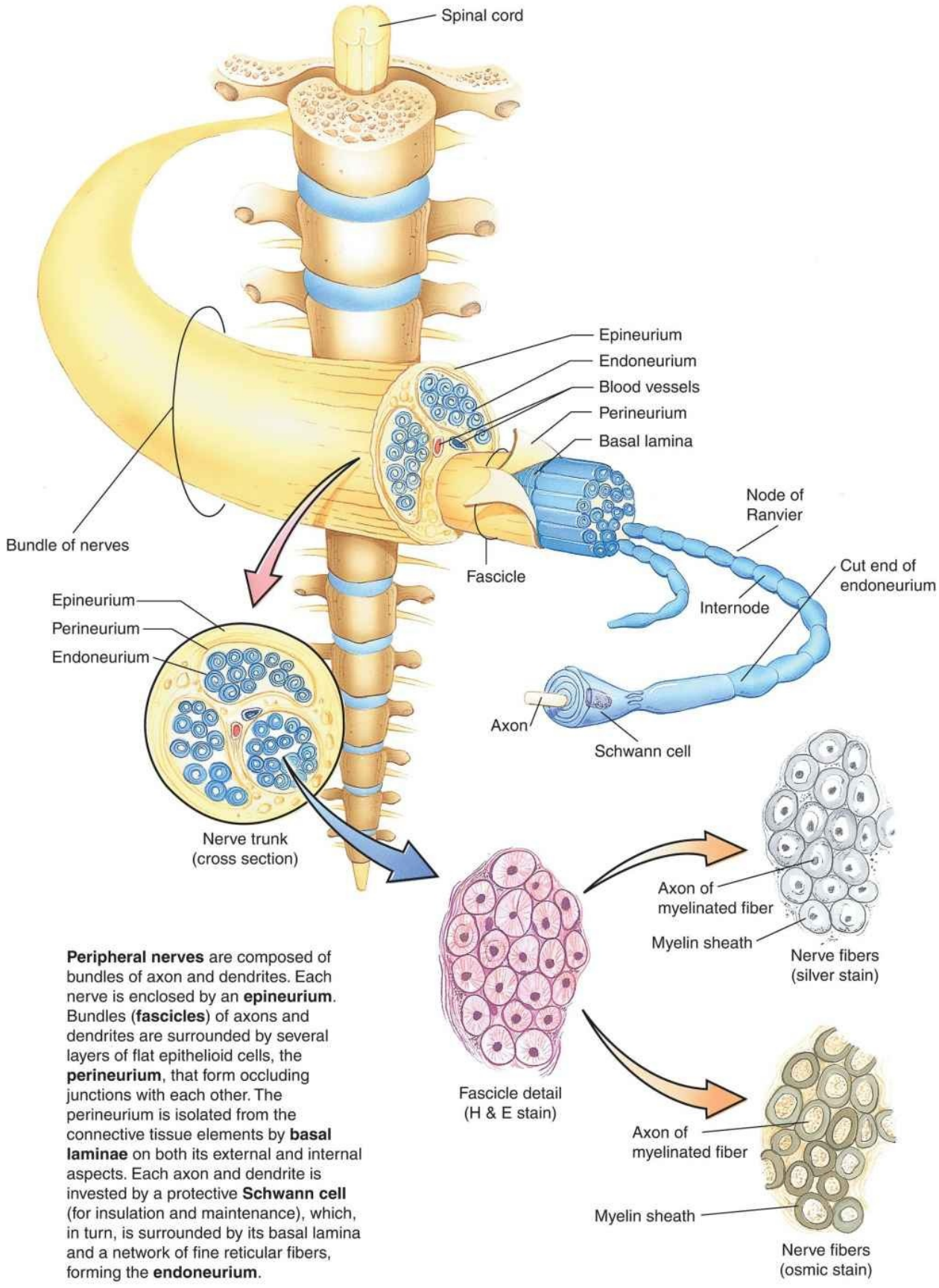

Peripheral nerves are composed of bundles of axon and dendrites. Each nerve is enclosed by an **epineurium**. Bundles (**fascicles**) of axons and dendrites are surrounded by several layers of flat epithelioid cells, the **perineurium**, that form occluding junctions with each other. The perineurium is isolated from the connective tissue elements by **basal laminae** on both its external and internal aspects. Each axon and dendrite is invested by a protective **Schwann cell** (for insulation and maintenance), which, in turn, is surrounded by its basal lamina and a network of fine reticular fibers, forming the **endoneurium**.

GRAPHIC 7-2 Neurons and Myoneural Junction

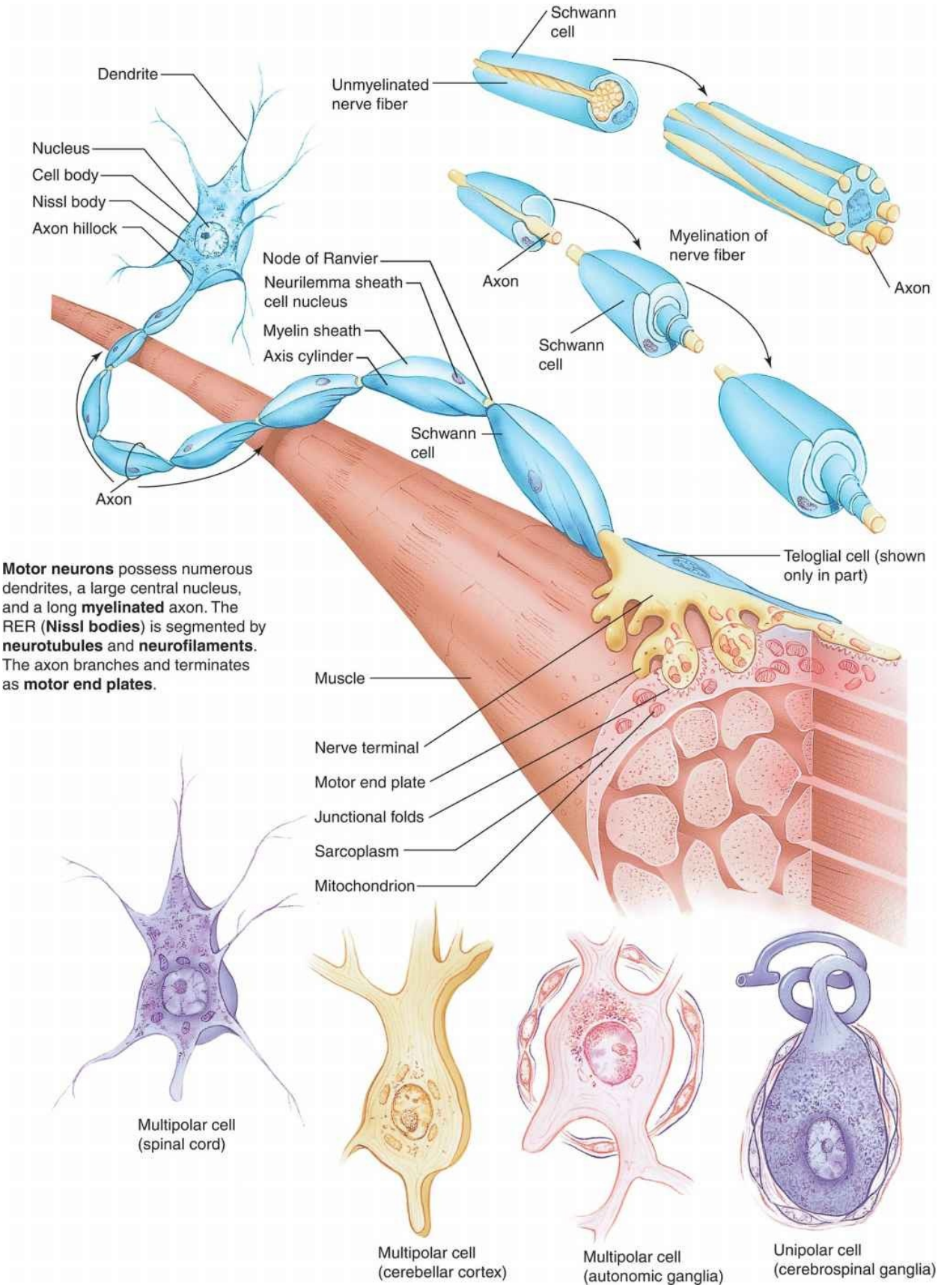

Motor neurons possess numerous dendrites, a large central nucleus, and a long **myelinated** axon. The RER (**Nissl bodies**) is segmented by **neurotubules** and **neurofilaments**. The axon branches and terminates as **motor end plates**.

PLATE 7-1 Spinal Cord

FIGURE 1 Spinal cord. x.s. Cat. Silver stain. Paraffin section. ×21.

The spinal cord is invested by a protective coating, the three-layered meninges. Its outermost fibrous layer, the **dura mater** (DM), is surrounded by epidural fat, not present in this photomicrograph. Deep to the dura is the **arachnoid** (A) with its **subarachnoid space** (SS), which is closely applied to the most intimate layer of the meninges, the vascular **pia mater** (PM). The spinal cord itself is organized into **white matter** (W) and **gray matter** (G). The former, which is peripherally located and does not contain nerve cell bodies, is composed of nerve fibers, most of which are myelinated, that travel up and down the cord. It is cellular, however, since it houses various types of glial cells. The centrally positioned gray matter contains the cell bodies of the neurons as well as the initial and terminal ends of their processes, many of which are not usually myelinated. These nerve cell processes and those of the numerous glial cells form an intertwined network of fibers that is referred to as the neuropil. The gray matter is subdivided into regions, namely, the **dorsal horn** (DH), the **ventral horn** (VH), and the gray commissure. The **central canal** (CC) of the spinal cord passes through the gray commissure, dividing it into dorsal and ventral components. Processes of neurons leave and enter the spinal cord as **ventral roots** (VR) and dorsal roots respectively. A region similar to the *BOXED AREA* is represented in Figure 2.

FIGURE 2 Spinal cord. x.s. White and gray matter. Human. Paraffin section. ×132.

This photomicrograph represents the *boxed region* of Figure 1. Observe that the interface between **white matter** (W) and **gray matter** (G) is readily evident (*asterisks*). The numerous nuclei (*arrowheads*) present in white matter belong to the various neuroglia, which support the axons and dendrites traveling up and down the spinal cord. The large **nerve cell bodies** (CB) in the ventral horn of the gray matter possess vesicular-appearing nuclei with dense, dark nucleoli. **Blood vessels** (BV), which penetrate deep into the gray matter, are surrounded by

processes of neuroglial cells, forming the blood–brain barrier, not visible in this photomicrograph. Small nuclei (*arrows*) in gray matter belong to the neuroglial cells, whose cytoplasm and cellular processes are not evident.

FIGURE 3 Spinal cord. x.s. Ventral horn. Human. Paraffin section. ×270.

The multipolar neurons and their various processes (*arrows*) are clearly evident in this photomicrograph of the ventral horn. Note the large **nucleus** (N) and dense **nucleolus** (n), both of which are characteristic of neurons. Observe the clumps of basophilic material, **Nissl bodies** (NB), that electron microscopy has demonstrated to be rough endoplasmic reticulum. The small nuclei belong to the various **neuroglial cells** (Ng), which, along with their processes and processes of the neurons, compose the **neuropil** (Np), the matted-appearing background substance of gray matter. The white spaces (*asterisks*) surrounding the soma and blood vessels are due to shrinkage artifacts.

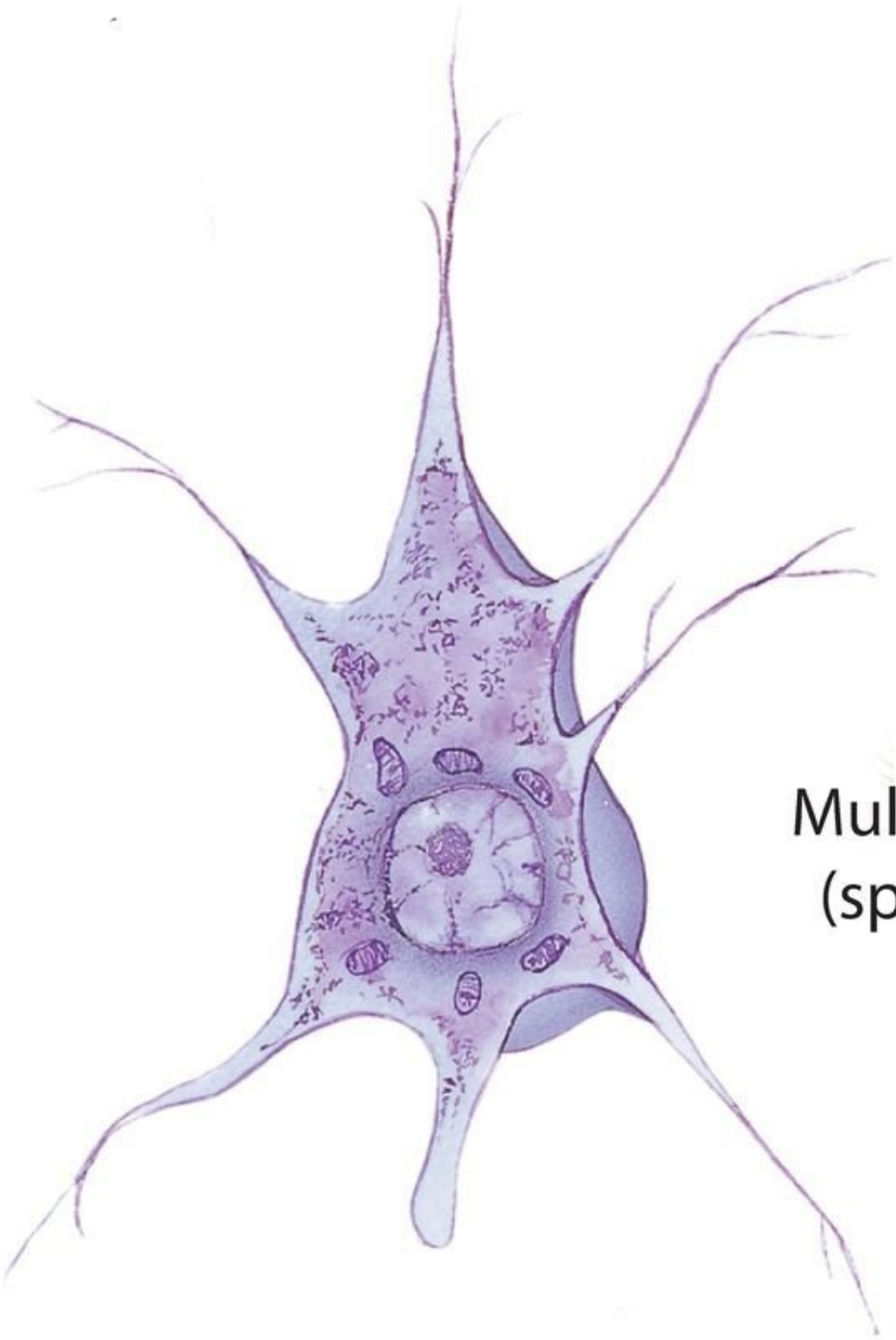

Multipolar cell
(spinal cord)

KEY

A	arachnoid	**G**	gray matter	**PM**	pia mater
BV	blood vessel	**N**	nucleus	**SS**	subarachnoid space
CB	nerve cell body	**n**	nucleolus	**VH**	ventral horn
CC	central canal	**NB**	Nissl body	**VR**	ventral root
DH	dorsal horn	**Ng**	neuroglial cell	**W**	white matter
DM	dura mater	**Np**	neuropil		

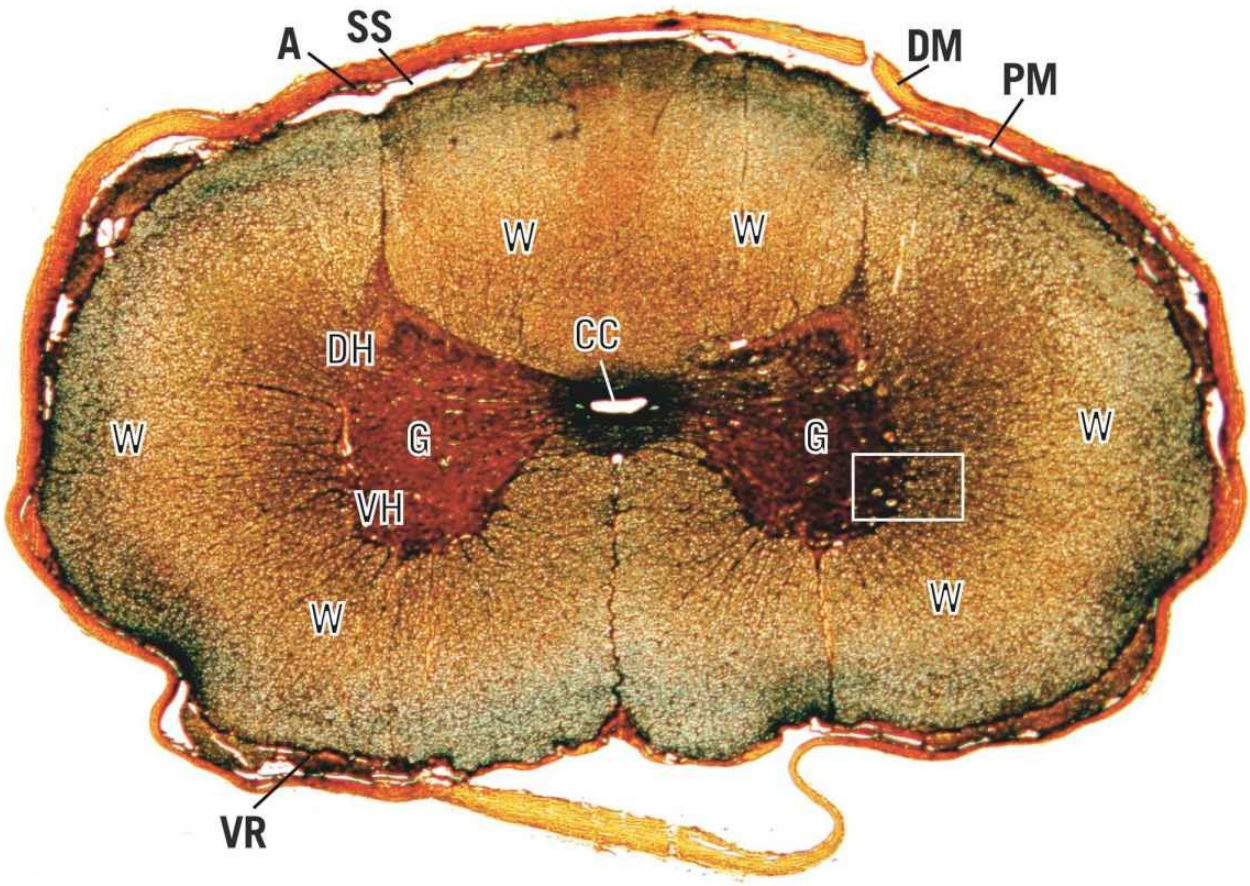

FIGURE 1

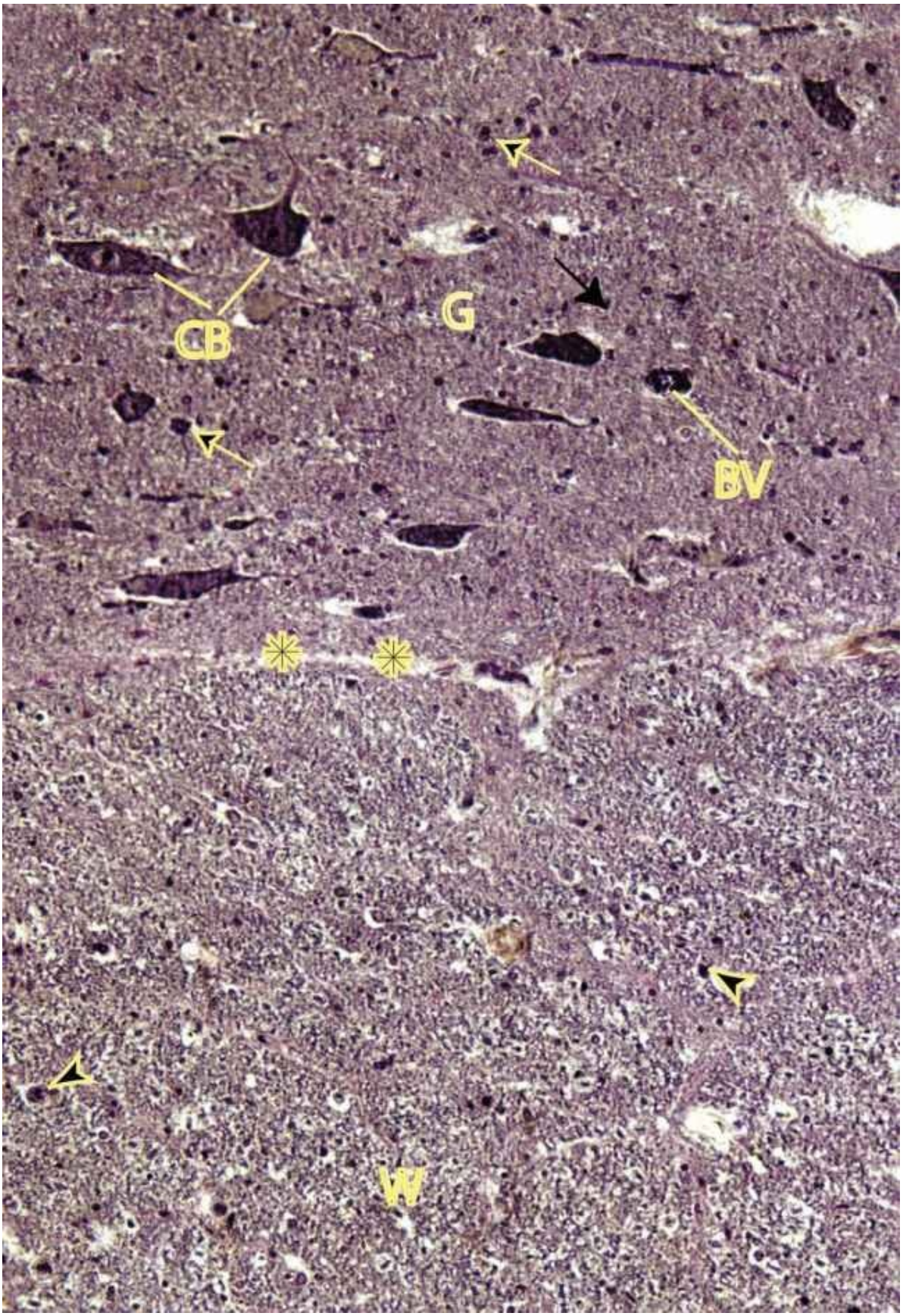
CB
G
BV
W

FIGURE 2

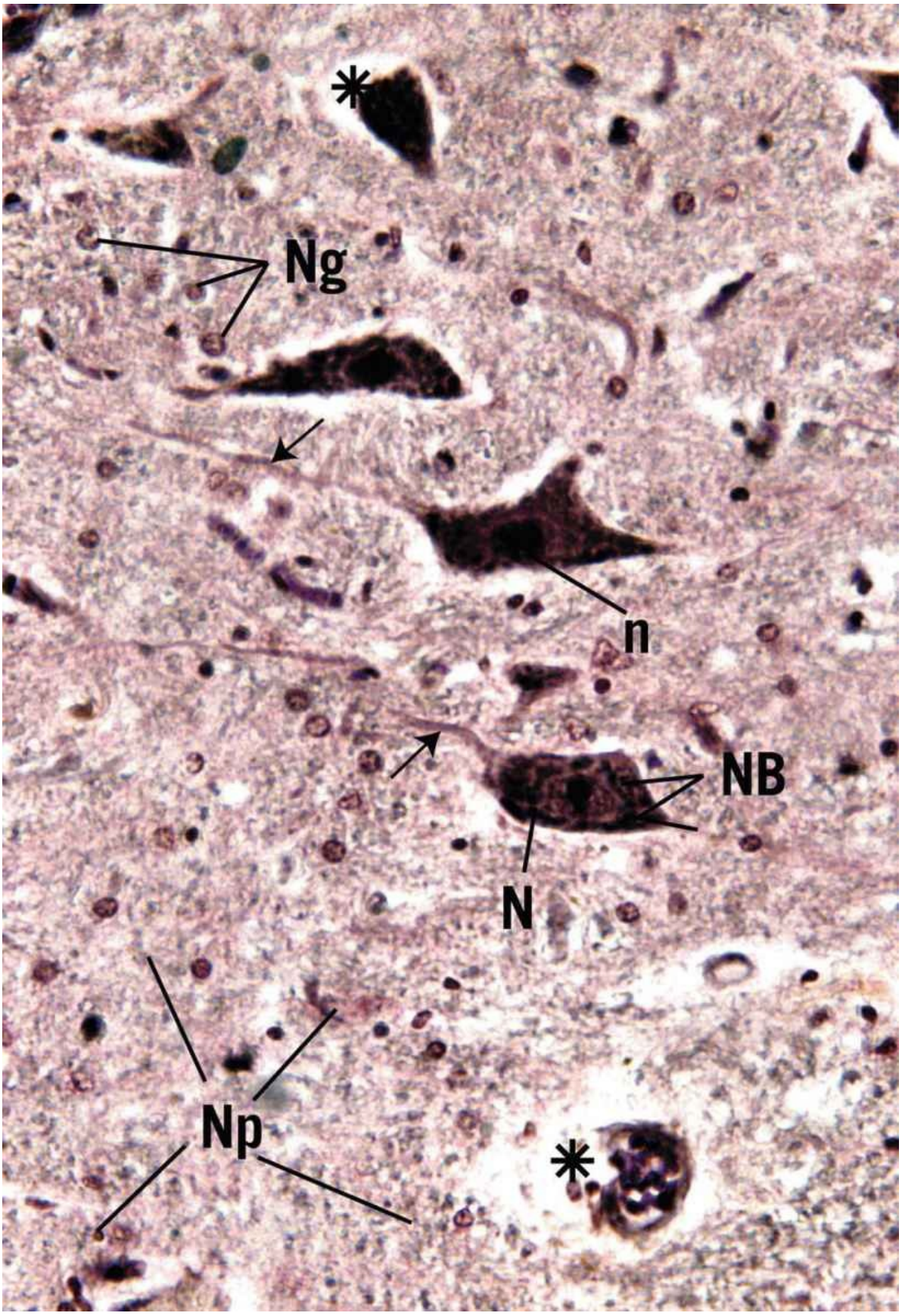
Ng
n
NB
N
Np

FIGURE 3

PLATE 7-2 Cerebellum, Synapse, Electron Microscopy

FIGURE 1 Cerebellum. Human. Paraffin section. ×14.

The cerebellum, in contrast to the spinal cord, consists of a core of **white matter** (W) and the superficially located **gray matter** (G). Although it is difficult to tell from this low-magnification photomicrograph, the gray matter is subdivided into three layers, the outer **molecular layer** (ML), a middle **Purkinje cell layer** (PL), and the inner **granular layer** (GL). The less dense appearance of the molecular layer is due to the sparse arrangement of nerve cell bodies, whereas the darker appearance of the granular layer is a function of the great number of darkly staining nuclei packed closely together. A region similar to the *boxed area* is represented in Figure 2.

FIGURE 2 Cerebellum. Human. Paraffin section. ×132.

This photomicrograph is taken from a region similar to the *boxed area* in Figure 1. The **granular layer** (GL) is composed of closely packed **granule cells** (GC), which, at first glance, resemble lymphocytes due to their dark, round nuclei. Interspersed among these cells are clear spaces called glomeruli or **cerebellar islands** (CI), where synapses occur between axons entering the cerebellum from outside and dendrites of granule cells. The **Purkinje cells** (PC) send their axons into the granular layer; their dendrites arborize in the **molecular layer** (ML). This layer also contains unmyelinated fibers from the granular layer as well as two types of cells, **basket cells** (BC) and the more superficially located **stellate cells** (SC). The surface of the cerebellum is invested by **pia matter** (PM), just barely evident in this photomicrograph. The *boxed area* is presented at a higher magnification in Figure 3.

FIGURE 3 Purkinje cell. Human cerebellum. Paraffin section. ×540.

This is a higher magnification of the *boxed area* of Figure 2. The **granular layer** (GL) of the cerebellum is composed of two cell types, the smaller **granule cells** (GC) and larger **Golgi type II cells** (G2). The flask-shaped **Purkinje cell** (PC) displays its large **nucleus** (N) and **dendritic tree** (D). Nuclei of numerous **basket cells** (BC) of the **molecular layer** (ML) as well as the **unmyelinated fibers** (UF) of the granule cells are well defined in this photomicrograph. These fibers make synaptic contact (*arrows*) with the dendritic processes of the Purkinje cells. *Inset*. **Astrocyte**. **Human cerebellum. Golgi stain. Paraffin section.** ×132. Note the numerous processes of this **fibrous astrocyte** (A) in the white matter of the cerebellum.

FIGURE 4 Synapse. Afferent terminals. Electron microscopy. ×16,200.

The lateral descending nucleus of the fifth cranial nerve displays a **primary afferent terminal** (AT) that is forming multiple synapses with **dendrites** (D) and **axons** (Ax). Observe the presence of **synaptic vesicles** (SV) in the postsynaptic axon terminals as well as the thickening of the membrane of the primary afferent terminal (*arrows*). This terminal also houses **mitochondria** (m) and **cisternae** (Ci) for the synaptic vesicles. (From Meszler RM. Fine structure and organization of the infrared receptor relays: lateral descending nucleus of V in Boidae and nucleus reticularis caloris in the rattlesnake. J Comp Neurol 1983;220:299–309.)

Multipolar cell (cerebellar cortex)

KEY

A	fibrous astrocyte	**G**	gray matter	**PC**	Purkinje cell
AT	primary afferent terminal	**G2**	Golgi type II cell	**PL**	Purkinje cell layer
Ax	axons	**GC**	granule cell	**PM**	pia mater
BC	basket cell	**GL**	granular layer	**SC**	stellate cell
CI	cerebellar island	**m**	mitochondrion	**SV**	synaptic vesicle
Ci	cistern	**ML**	molecular layer	**UF**	unmyelinated fiber
D	dendrite	**N**	nucleus	**W**	white matter

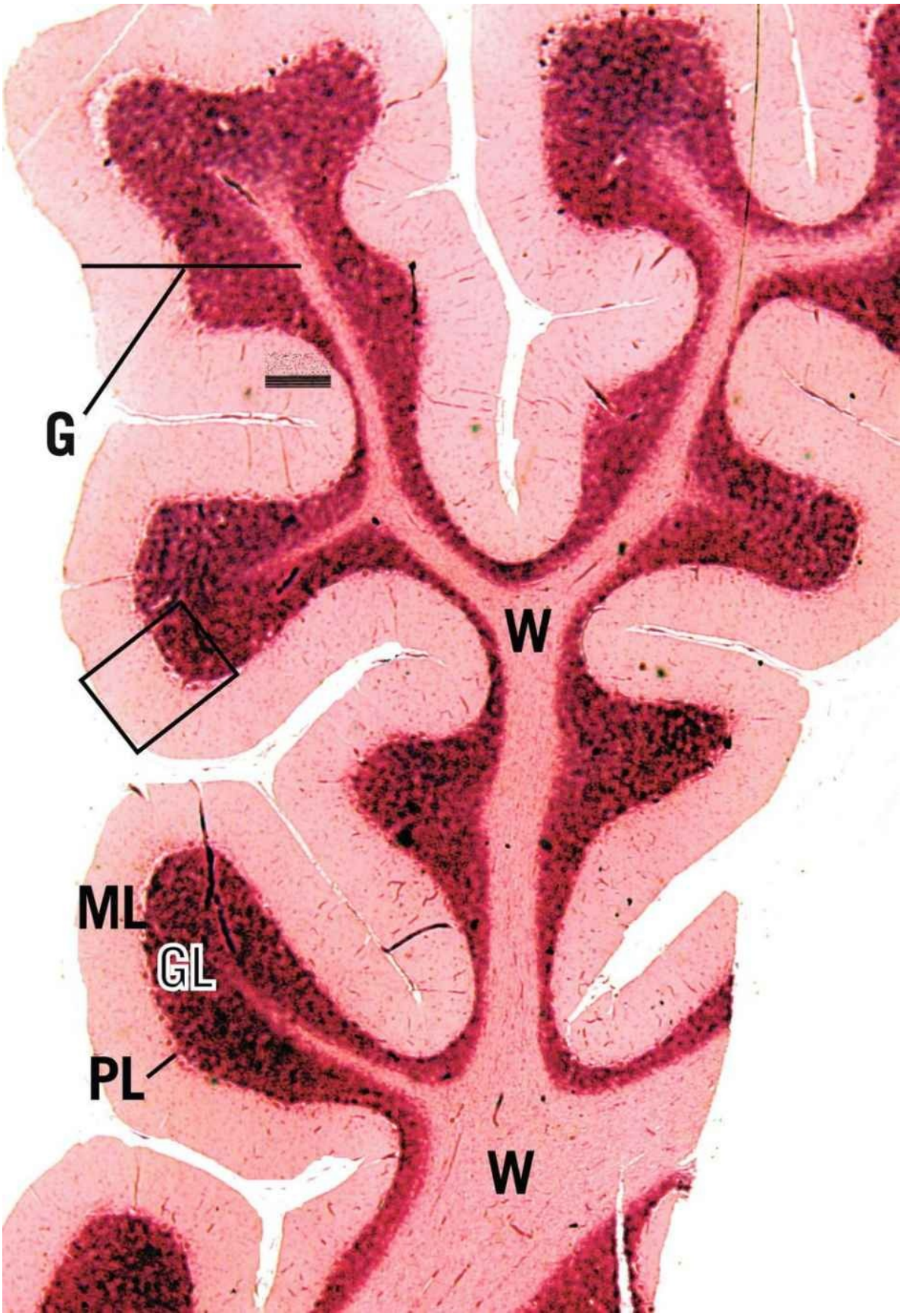
G
W
ML
GL
PL
W

FIGURE 1

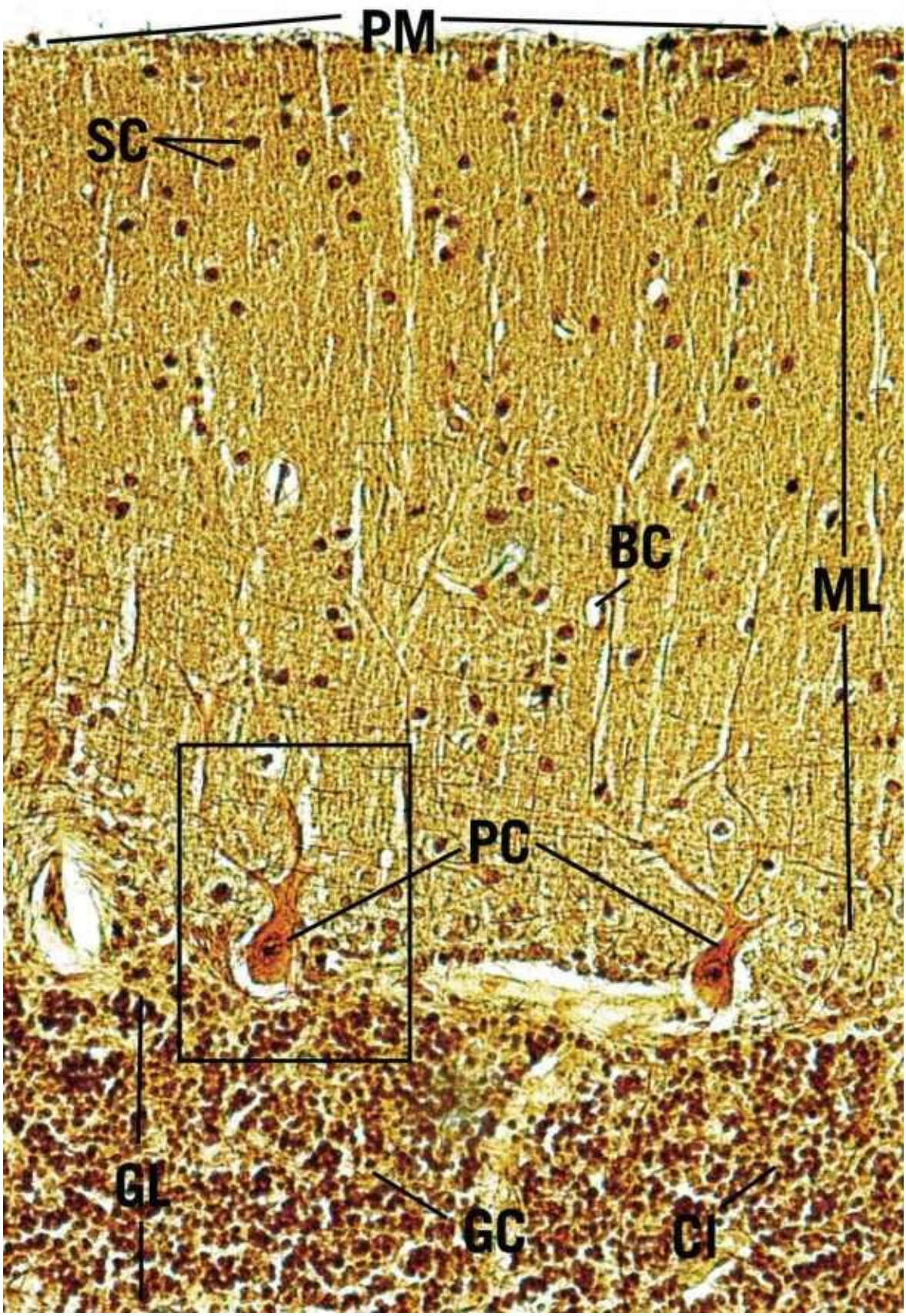
PM
SC
BC
ML
PC
GL
GC
CI

FIGURE 2

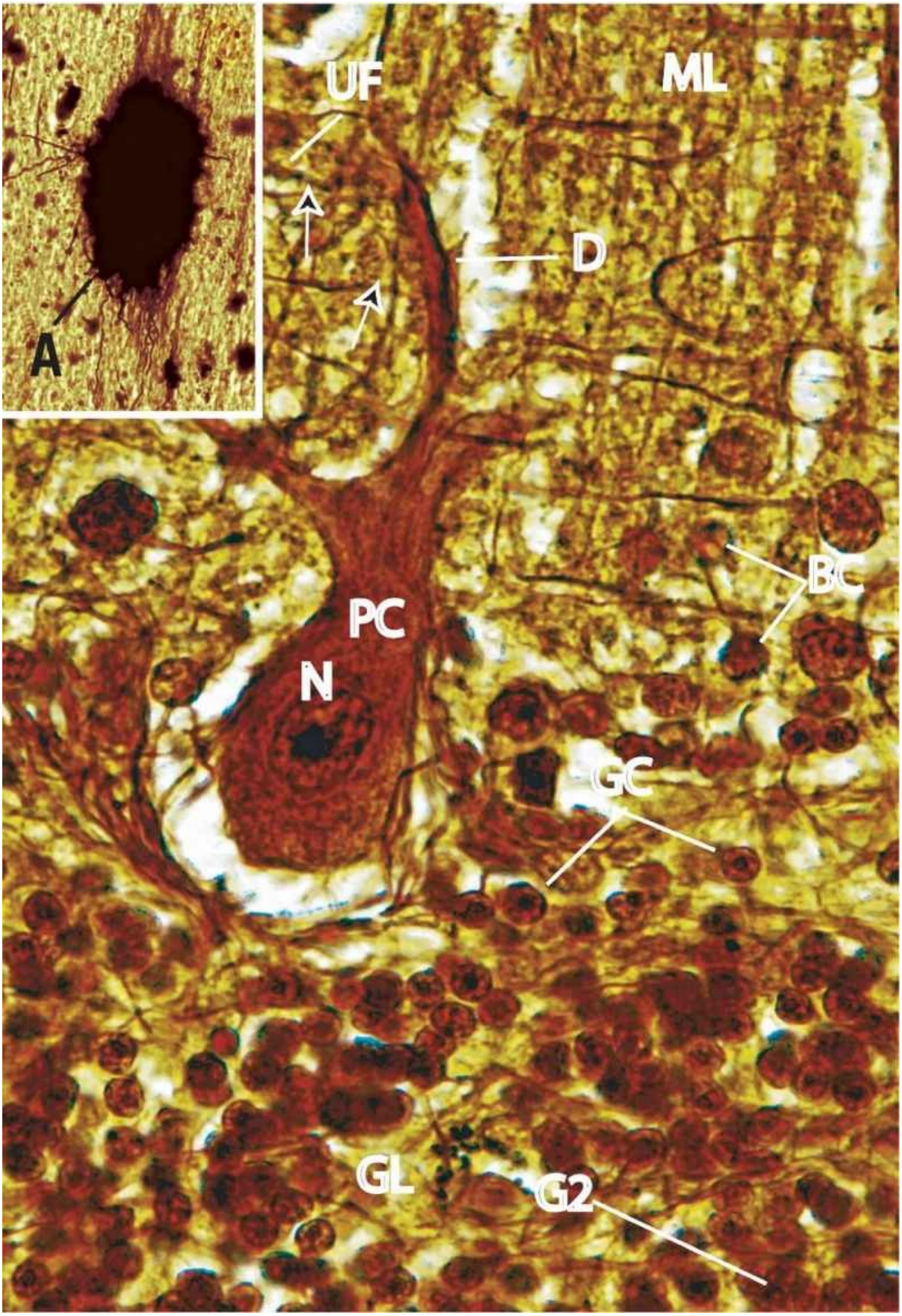
UF
ML
D
A
PC
N
BC
GC
GL
G2

FIGURE 3

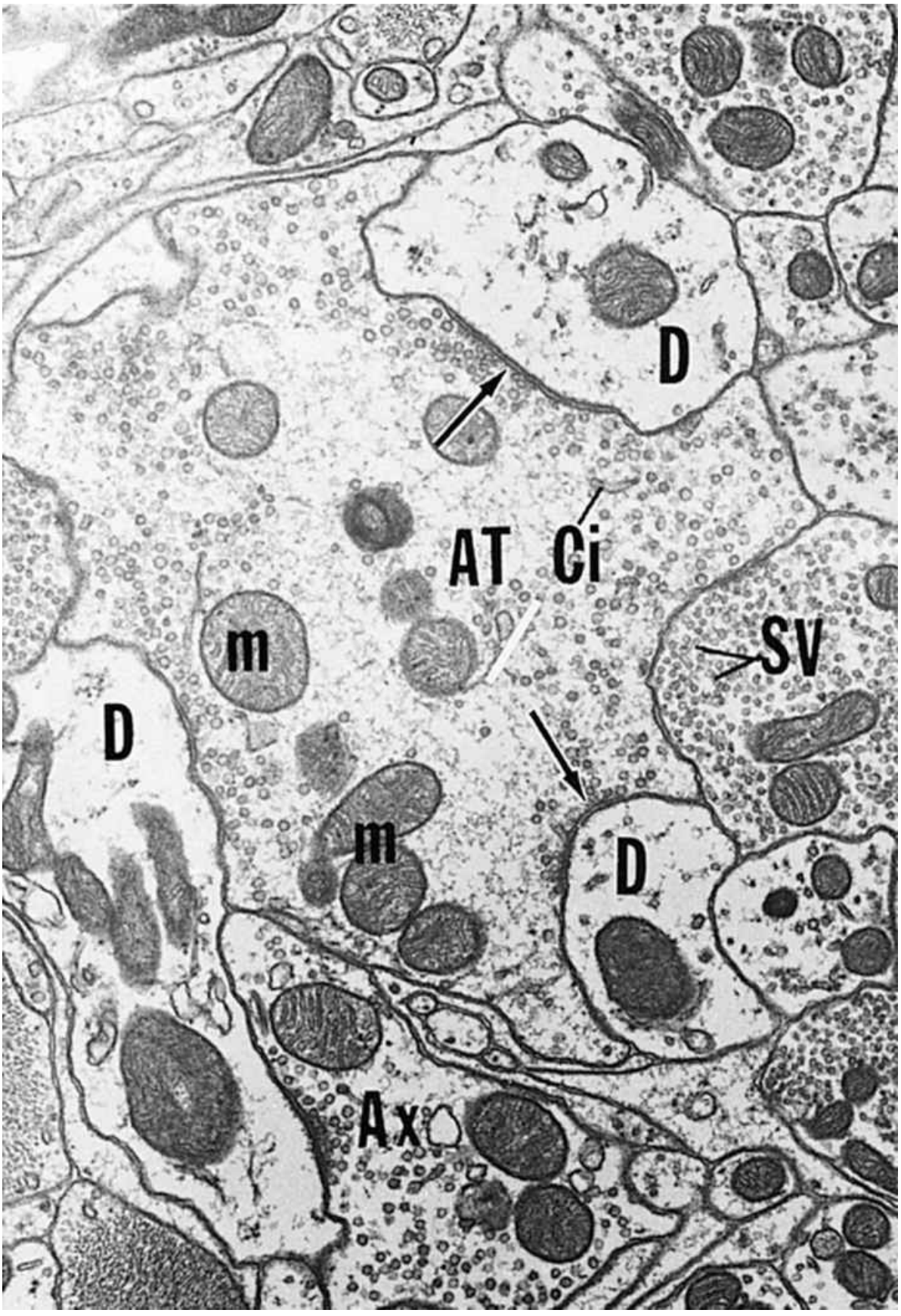
D
AT
Ci
SV
m
D
m
D
Ax

FIGURE 4

PLATE 7-3 Cerebrum, Neuroglial Cells

FIGURES 1 and 2 Cerebrum. Human. Paraffin section. ×132.

These figures represent a montage of the entire human cerebral cortex and some of the underlying **white matter** (W) at a low magnification. Observe that the numerous **blood vessels** (BV) that penetrate the entire cortex are surrounded by a clear area (*arrow*), which is due to shrinkage artifact. The six layers of the cortex are not clearly defined but are approximated by brackets. The **pia mater** (PM), covering the surface of the cortex, is a vascular tissue that provides larger blood vessels as well as **capillaries** (Ca) that penetrate the brain tissue. Layer one of the cortex is known as the **molecular layer** (1), which contains numerous fibers and only a few neuron cell bodies. It is difficult to distinguish these soma from the neuroglial cells at this magnification. The second, **external granular layer** (2) is composed of small **granule cells** (GC) as well as many **neuroglial cells** (Ng). The third layer is known as the **external pyramidal layer** (3), which is the thickest layer in this section of the cerebral cortex. It consists of **pyramidal cells** (Py) and some **granule cells** (GC) as well as numerous **neuroglia** (Ng) interspersed among the soma and fibers. The fourth layer, the **internal granular layer** (4), is a relatively narrow band whose cell population consists mostly of small and a few large **granule cells** (GC) and the ever-present **neuroglial cells** (Ng). The **internal pyramidal layer** (5) houses medium and large **pyramidal cells** (Py) as well as the ubiquitous **neuroglia** (Ng), whose nuclei appear as small dots. Although not evident in this preparation, nerve fibers of the internal band of Baillarger pass horizontally through this layer, whereas those of the external band of Baillarger traverse the internal granular layer. The deepest layer of the cerebral cortex is the **multiform layer** (6), which contains cells of various shapes, many of which are fusiform in morphology. Neuroglial cells and Martinotti cells are also present in this layer but cannot be distinguished from each other at this magnification. The **white matter** (W) appears very cellular, due to the nuclei of the numerous neuroglial cells supporting the cell processes derived from and traveling to the cortex.

FIGURE 3 Astrocytes. Silver stain. Paraffin section. ×132.

This photomicrograph of the white matter of the cerebrum presents a matted appearance due to the interweaving of various nerve cell and glial cell processes. Note also the presence of two **blood vessels** (BV) passing horizontally across the field. The long processes of the **fibrous astrocytes** (FA) approach the blood vessels (*arrows*).

FIGURE 4 Microglia. Silver stain. Paraffin section. ×540.

This photomicrograph is of a section of the cerebral cortex, demonstrating **nuclei** (N) of nerve cells as well as the presence of **microglia** (Mi). Note that microglia are very small and possess a dense **nucleus** (N) as well as numerous cell processes (*arrows*).

KEY

BV	blood vessel	**Ng**	neuroglial cell	**3**	external pyramidal layer
Ca	capillary	**PM**	pia mater	**4**	internal granular layer
FA	fibrous astrocyte	**Py**	pyramidal cell	**5**	internal pyramidal layer
GC	granule cell	**W**	white matter	**6**	multiform layer
Mi	microglia	**1**	molecular layer		
N	nucleus	**2**	external granular layer		

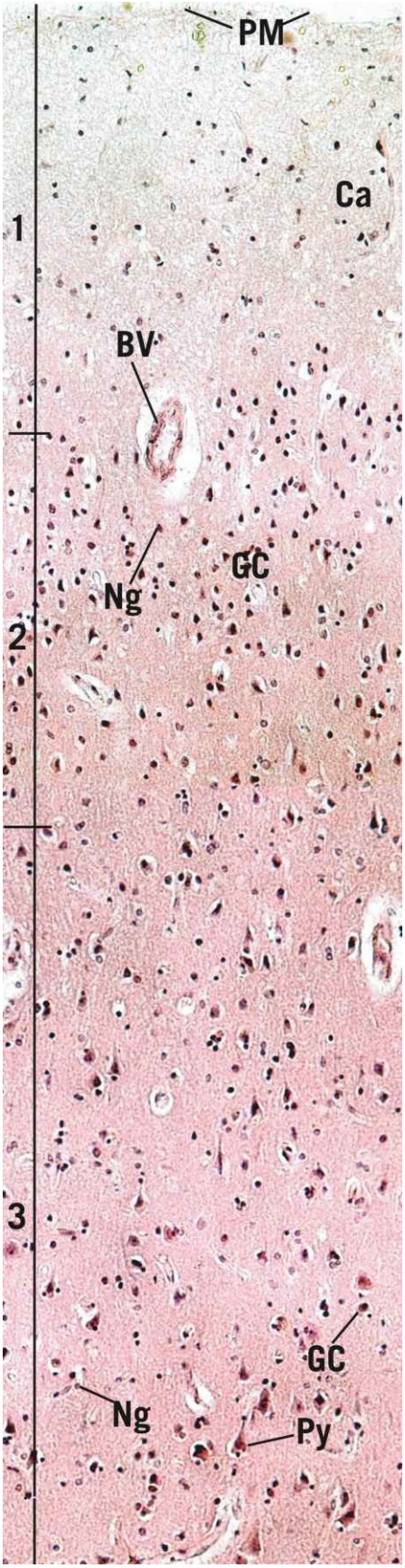
PM
Ca
1
BV
Ng
GC
2
3
GC
Ng
Py

FIGURE 1

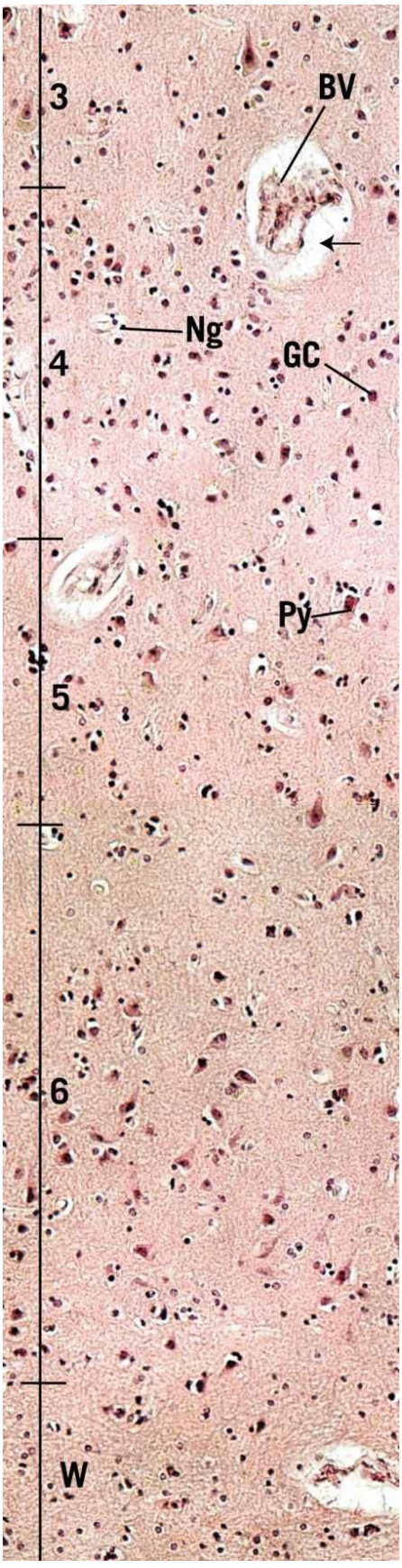
3
BV
Ng
4
GC
Py
5
6
W

FIGURE 2

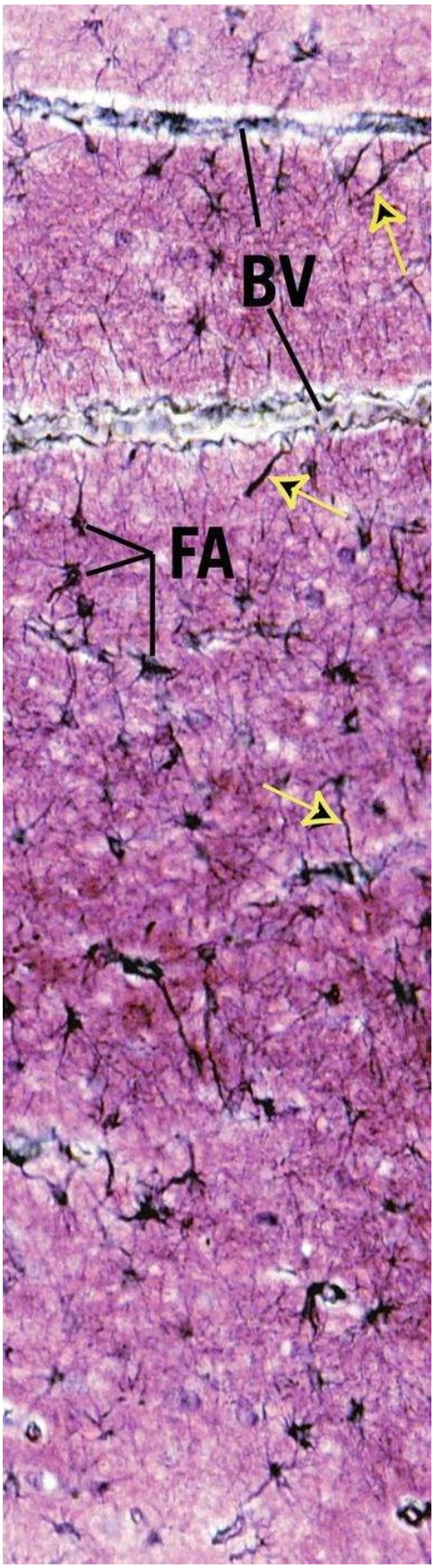
BV
FA

FIGURE 3

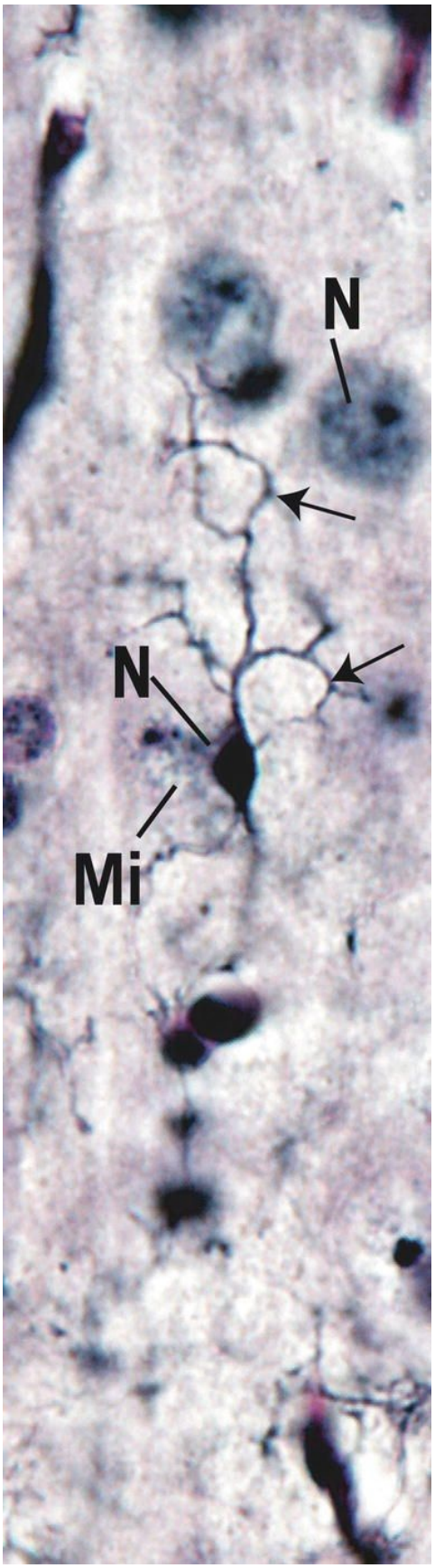
N
N
Mi

FIGURE 4

PLATE 7-4 Sympathetic Ganglia, Sensory Ganglia

FIGURE 1 Sympathetic ganglion. l.s. Paraffin section. ×132.

Sympathetic ganglia are structures that receive axons of presynaptic cells, whose somata are within the CNS. Located within the ganglion are somata of postsynaptic neurons upon which the presynaptic cell axons synapse. These ganglia are enveloped by a collagenous connective tissue **capsule** (C), which sends **septa** (S) containing **blood vessels** (BV) within the substance of the ganglion. The arrangement of the cell bodies of the **multipolar neurons** (MN) within the ganglion appears to be haphazard. This very vascular structure contains numerous nuclei that belong to **endothelial cells** (E), intravascular **leukocytes** (L), **fibroblasts** (F), **Schwann cells** (ScC), and those of the **supporting cells** (SS) surrounding the nerve cell bodies. A region similar to the *boxed area* is presented in Figure 2.

FIGURE 2 Sympathetic ganglion. l.s. Paraffin section. ×540.

This photomicrograph presents a higher magnification of a region similar to the *boxed area* of Figure 1. Although neurons of the sympathetic ganglion are multipolar, their processes are not evident in this specimen stained with hematoxylin and eosin. The **nucleus** (N), with its prominent **nucleolus** (n), is clearly visible. The cytoplasm contains **lipofuscin** (Li), a yellowish pigment that is prevalent in neurons of older individuals. The clear space between the soma and the **supporting cells** (SS) is a shrinkage artifact. Note the numerous **blood vessels** (BV) containing red blood cells (*arrows*) and a **neutrophil** (Ne).

FIGURE 3 Sensory ganglion. l.s. Human. Paraffin section. ×132.

The dorsal root ganglion provides a good representative example of a sensory ganglion. It possesses a **vascular** (BV) connective tissue **capsule** (C), which also

envelops its sensory root. The neurons of the dorsal root ganglion are pseudounipolar in morphology; therefore, their **somata** (So) appear spherical in shape. The **fibers** (f), many of which are myelinated, alternate with rows of cell bodies. Note that some somata are large (*arrow*), whereas others are small (*arrowhead*). Each soma is surrounded by neuroectodermally derived **capsule cells** (Cc). A region similar to the *boxed area* is presented at a high magnification in Figure 4.

FIGURE 4 Sensory ganglion. l.s. Human. Paraffin section. ×270.

This photomicrograph is a higher magnification of a region similar to the *boxed area* of Figure 3. The spherical cell bodies display their centrally located **nuclei** (N) and **nucleoli** (n). Observe that both small (*arrowheads*) and large (*arrows*) somata are present in the field and that the nuclei are not always in the plane of section. Hematoxylin and eosin stains the somata a more or less homogeneous pink, so that organelles such as Nissl substance are not visible. However, the nuclei and cytoplasm of **capsule cells** (Cc) are clearly evident. Moreover, the small, elongated, densely staining nuclei of **fibroblasts** (F) are also noted to surround somata, just peripheral to the capsule cells. **Axons** (Ax) of myelinated nerve fibers belong to the large pseudounipolar neurons.

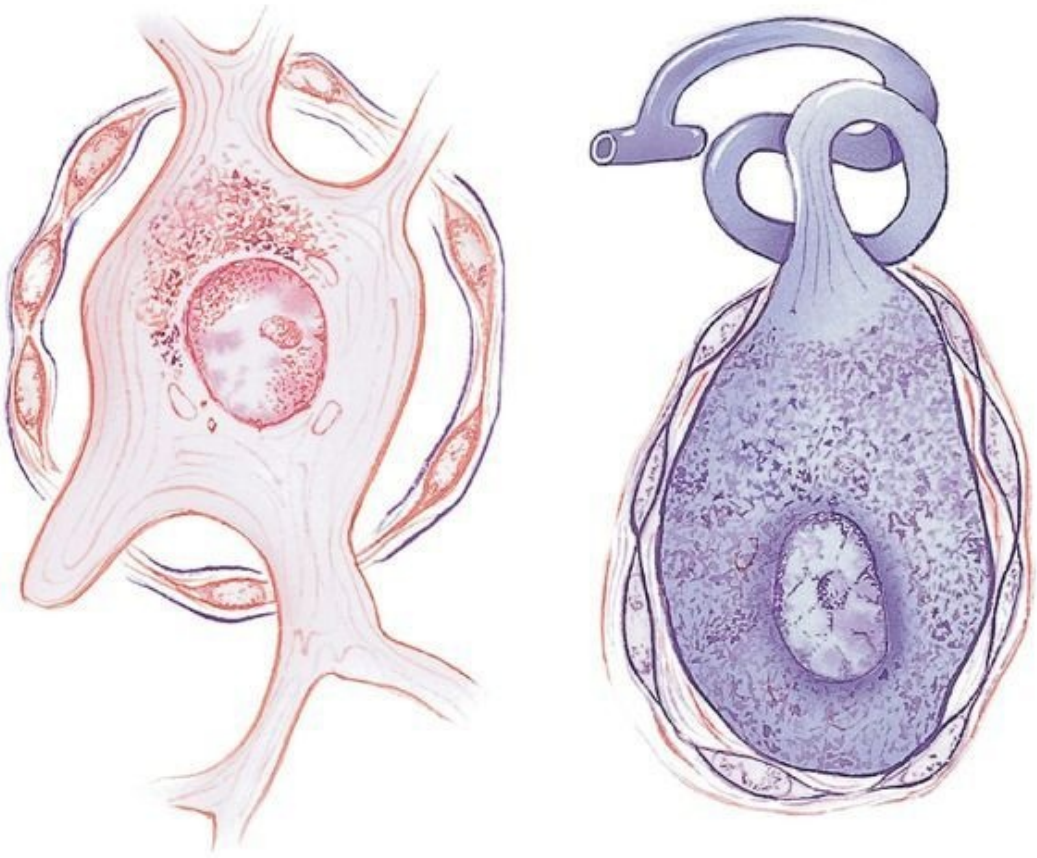

Multipolar cell (autonomic ganglia)

Unipolar cell (pseudounipolar cell from dorsal root ganglion)

KEY

Ax	axon	**f**	nerve fiber	**Ne**	neutrophil
BV	blood vessel	**L**	leukocyte	**S**	septum
C	capsule	**Li**	lipofuscin	**ScC**	Schwann cell
Cc	capsule cell	**n**	nucleolus	**So**	soma
E	endothelial cell	**MN**	multipolar neuron	**SS**	supporting cell
F	fibroblast	**N**	nucleus		

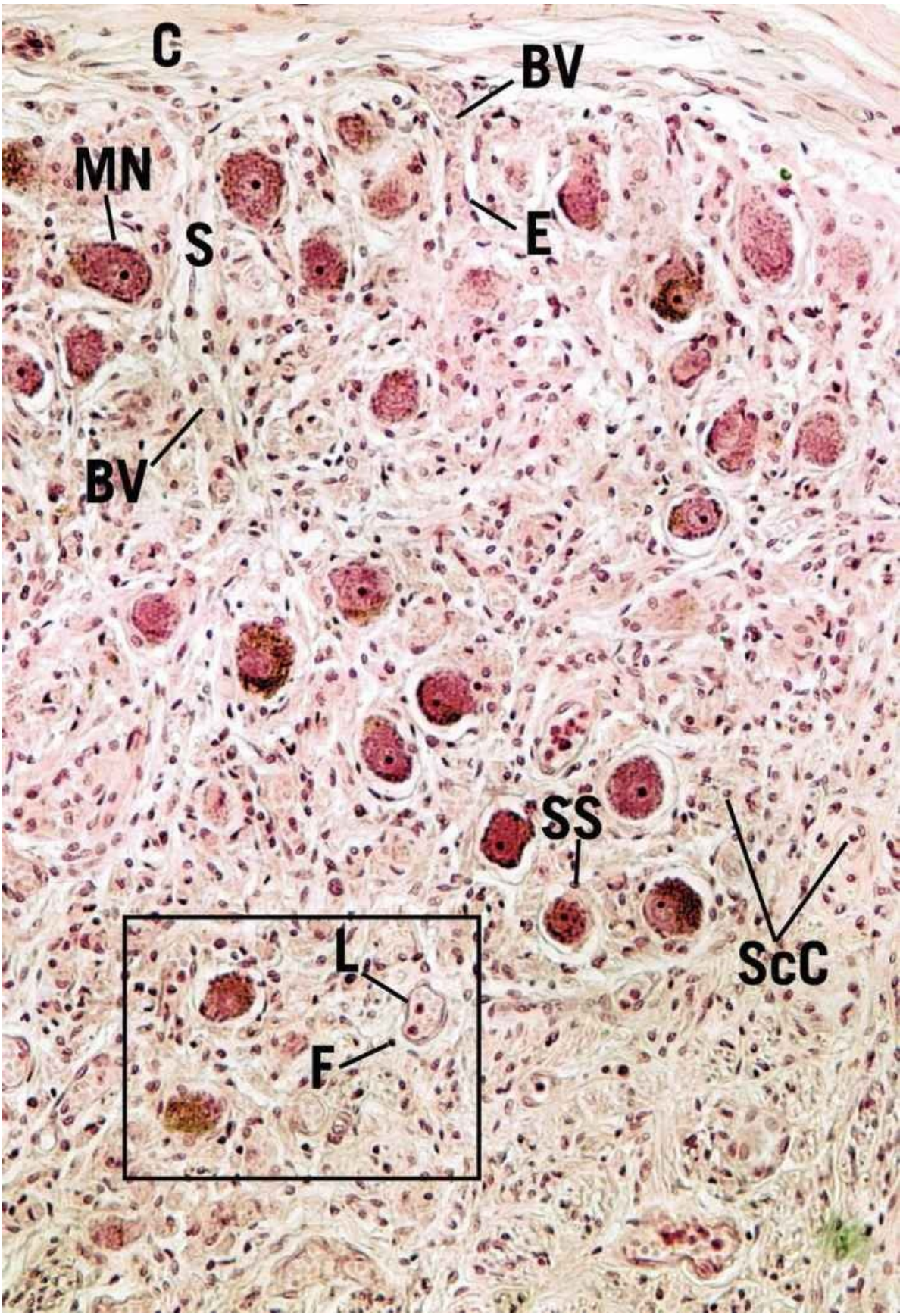
C
BV
MN
S
E
BV
SS
ScC
L
F

FIGURE 1

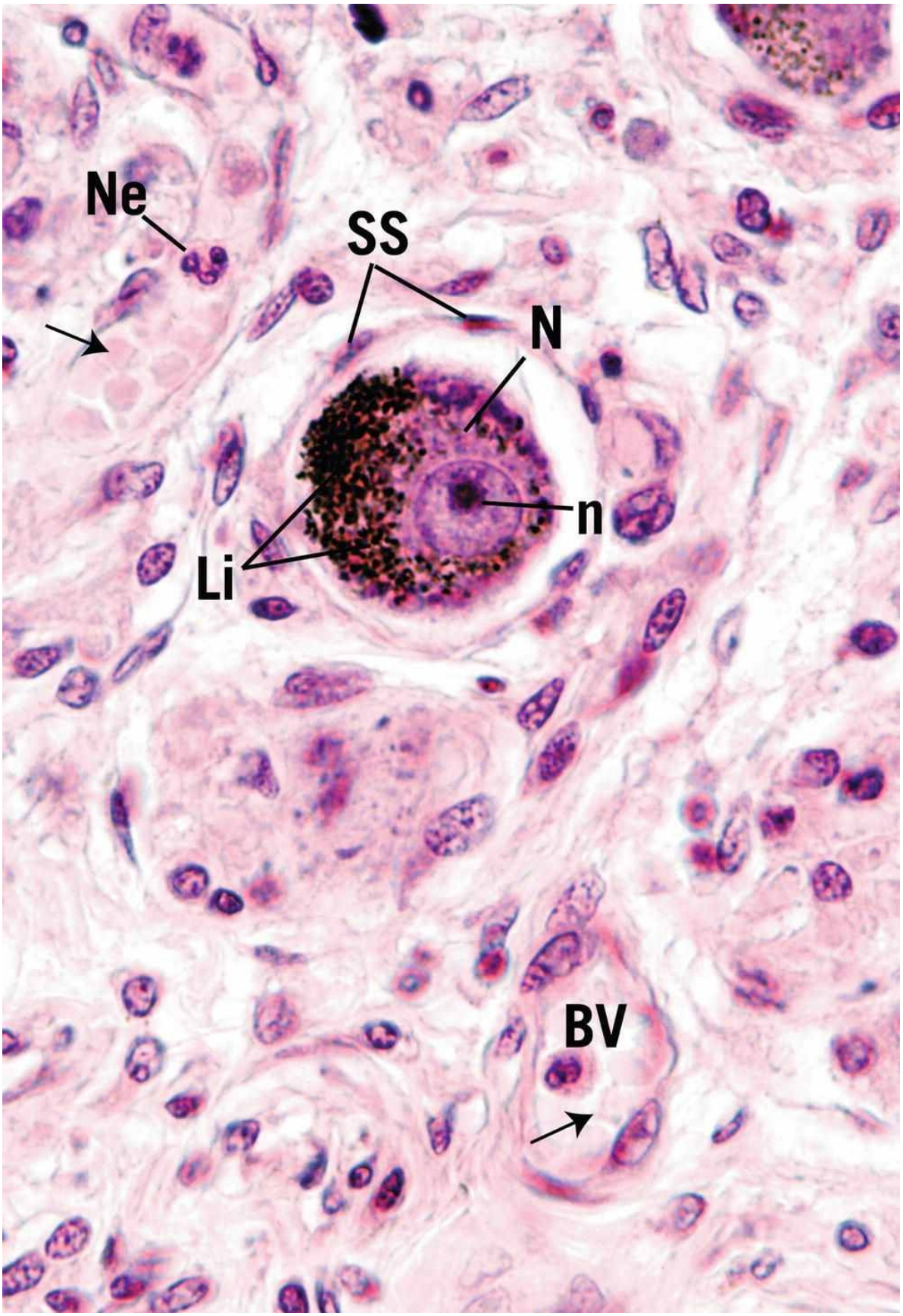
Ne
SS
N
n
Li
BV

FIGURE 2

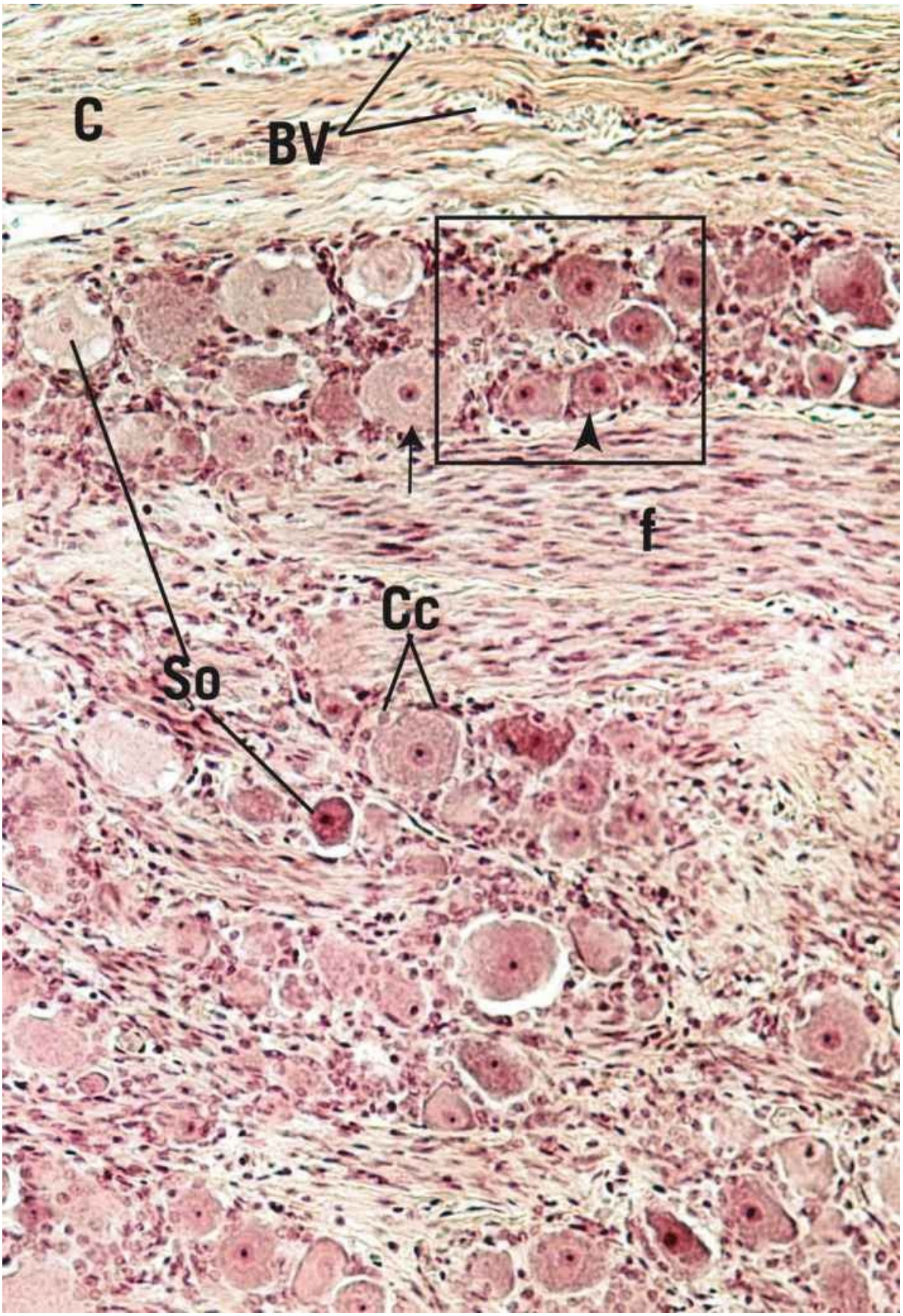
C
BV
f
Cc
So

FIGURE 3

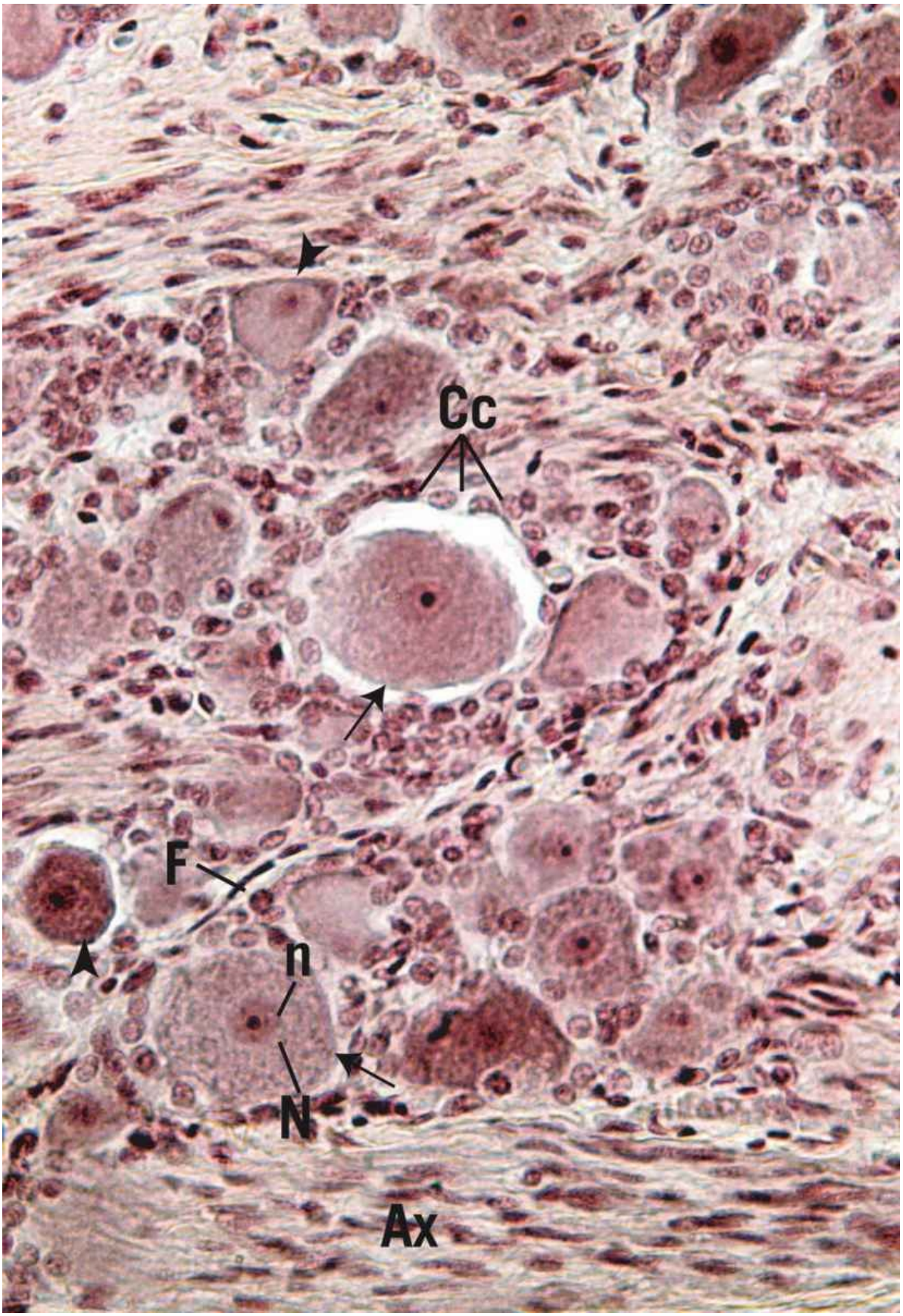
Cc
F
n
N
Ax

FIGURE 4

PLATE 7-5 Peripheral Nerve, Choroid Plexus

FIGURE 1a Peripheral nerve. l.s. Monkey. Plastic section. ×132.

The longitudinal section of the peripheral nerve fascicle presented in this photomicrograph is enveloped by its **perineurium** (P), composed of an outer **connective tissue layer** (CT) and an inner layer of flattened **epithelioid cells** (E). The perineurium conducts small **blood vessels** (BV), which are branches of larger vessels traveling in the surrounding epineurium, a structure composed of loose connective tissue with numerous fat cells. The peripheral nerve is composed of numerous nonmyelinated and myelinated nerve fibers, an example of which is presented in **Figure 1b**. The dense nuclei (*arrows*) within the nerve fascicle belong to Schwann cells and endoneurial cells. A region similar to the *boxed area* is presented in Figure 2.

FIGURE 1b Teased, myelinated nerve fiber. Paraffin section. l.s. ×540.

This longitudinal section of a single myelinated nerve fiber displays its **axon** (Ax) and the neurokeratin network, the remnants of the dissolved **myelin** (M). Note the **node of Ranvier** (NR), a region where two Schwann cells meet. It is here, where the axon is not covered by myelin, that saltatory conduction of impulses occur. Observe that **Schmidt-Lanterman incisures** (SL) are clearly evident. These are regions where the cytoplasm of Schwann cells is trapped in the myelin sheath.

FIGURE 2 Peripheral nerve. l.s. Paraffin section. ×270.

This is a higher magnification of a region similar to the *boxed area* of Figure 1a. A distinguishing characteristic of longitudinal sections of peripheral nerves is that they appear to follow a zigzag course, particularly evident in this

photomicrograph. The sinuous course of these fibers is accentuated by the presence of nuclei of **Schwann cells** (ScC), **fibroblasts** (F), and endothelial cells of capillaries belonging to the endoneurium. Many of these nerve fibers are **myelinated** (M) as corroborated by the presence of the **nodes of Ranvier** (NR) and myelin proteins around the **axons** (Ax).

FIGURE 3 Peripheral nerve. x.s. Paraffin section. ×132.

This transverse section presents portions of two fascicles, each surrounded by **perineurium** (P). The intervening loose connective tissue of the epineurium with its blood vessels is clearly evident. The perineurium forms a **septum** (S), which subdivides this fascicle into two compartments. Note that the **axons** (Ax) are in the center of the **myelin sheath** (MS) and occasionally a crescent-shaped nucleus of a **Schwann cell** (ScC) is evident. The denser, smaller nuclei (*arrows*) belong to endoneurial cells. *Inset*. **Peripheral nerve. x.s. Silver stain. Paraffin section.** ×540. Silver-stained sections of myelinated nerve fibers have the large, clear spaces (*arrow*) that indicate the dissolved myelin. The **axons** (Ax) stain well as dark, dense structures, and the delicate **endoneurium** (En) is also evident.

FIGURE 4 Choroid plexus. Paraffin section. ×270.

The choroid plexus, located within the ventricles of the brain, is responsible for the formation of cerebrospinal fluid. This structure is composed of tufts of **capillaries** (Ca) whose tortuous course is followed by **villi** (Vi) of the simple cuboidal **choroid plexus epithelium** (cp). The **connective tissue core** (CT) of the choroid plexus is contributed by pia-arachnoid, whereas the simple cuboidal epithelium is modified ependymal lining of the ventricle. The clear spaces surrounding the choroid plexus belong to the ventricle of the brain.

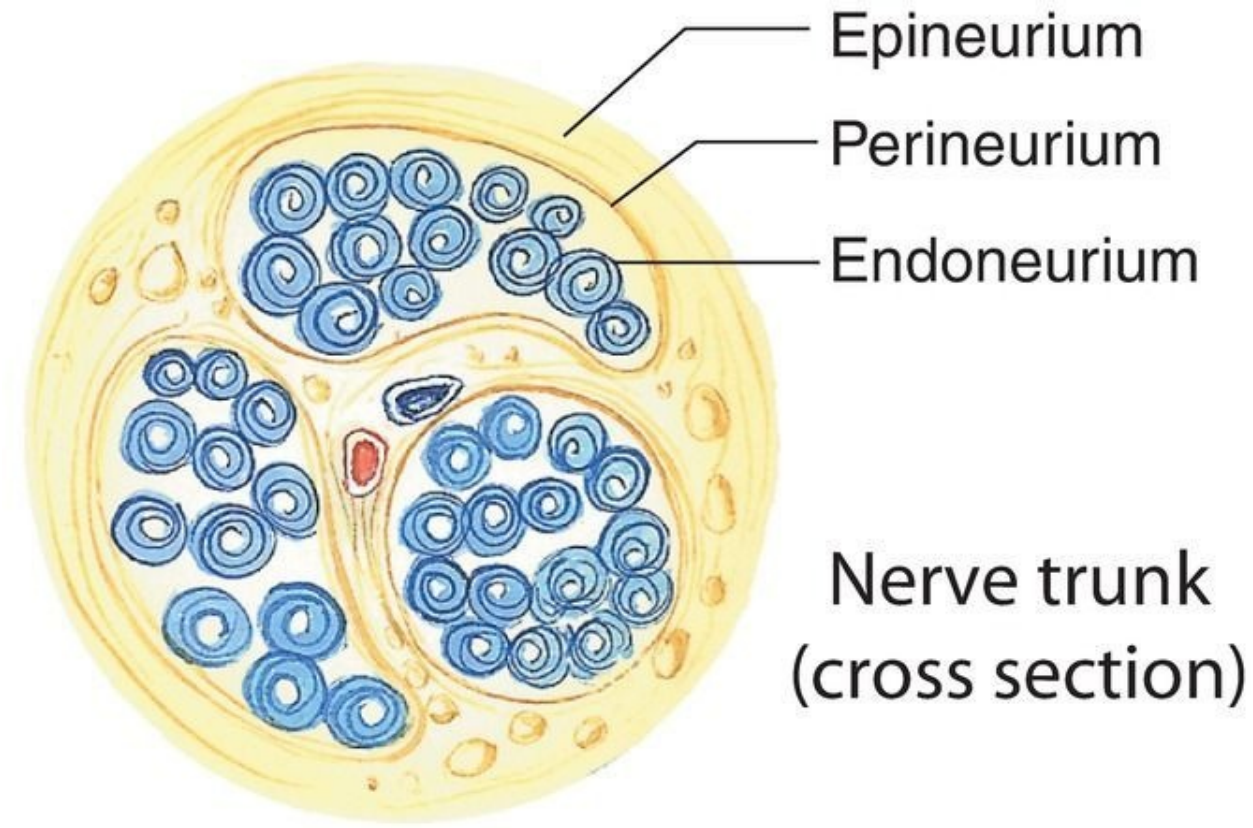

KEY

Ax	axon	**En**	endoneurium	**S**	septum
Ca	capillary	**F**	fibroblast	**ScC**	Schwann cell
cp	choroid plexus epithelium	**M**	myelin	**SL**	Schmidt-Lanterman incisure
		MS	myelin sheath		
CT	connective tissue	**NR**	node of Ranvier	**Vi**	villus
E	epithelioid cell	**P**	perineurium		

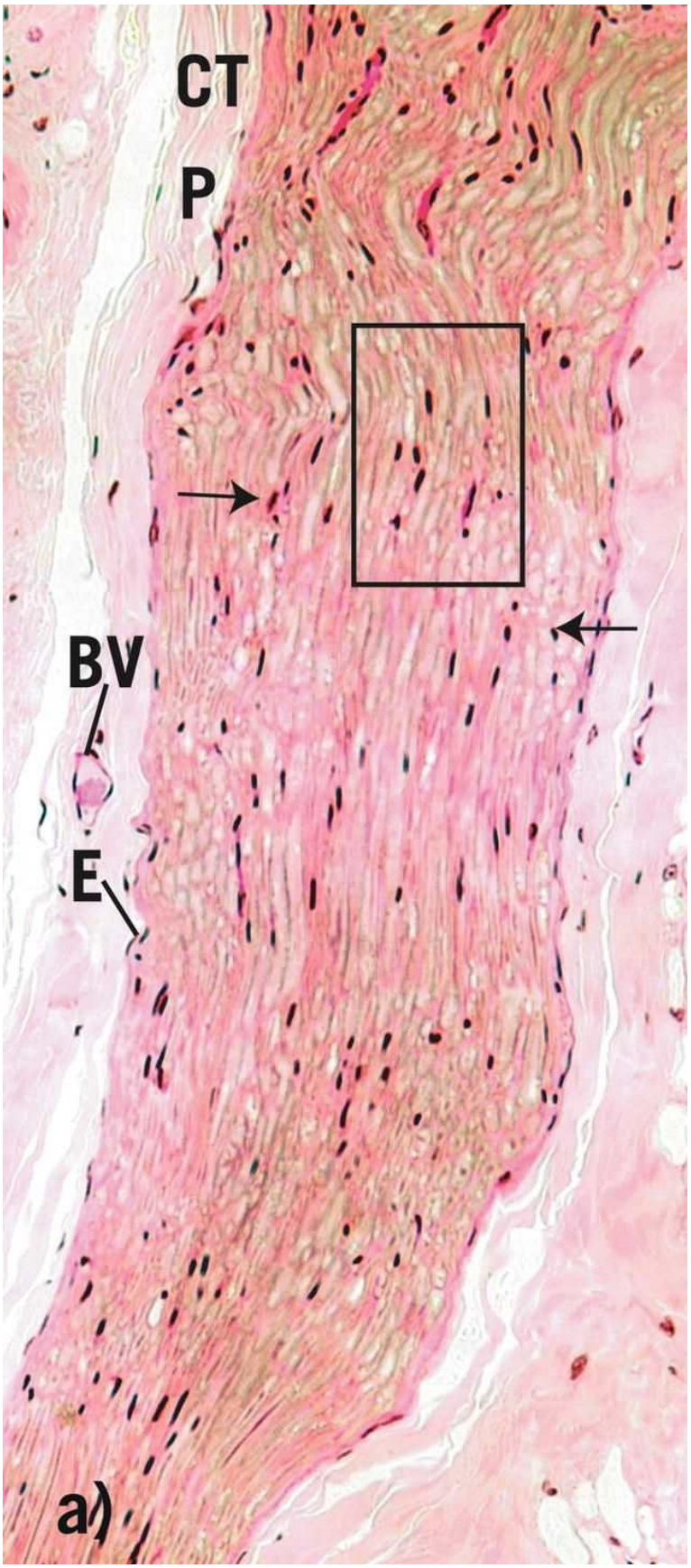
CT
P
BV
E
a)

M
SL
Ax
NR
b)

FIGURE 1

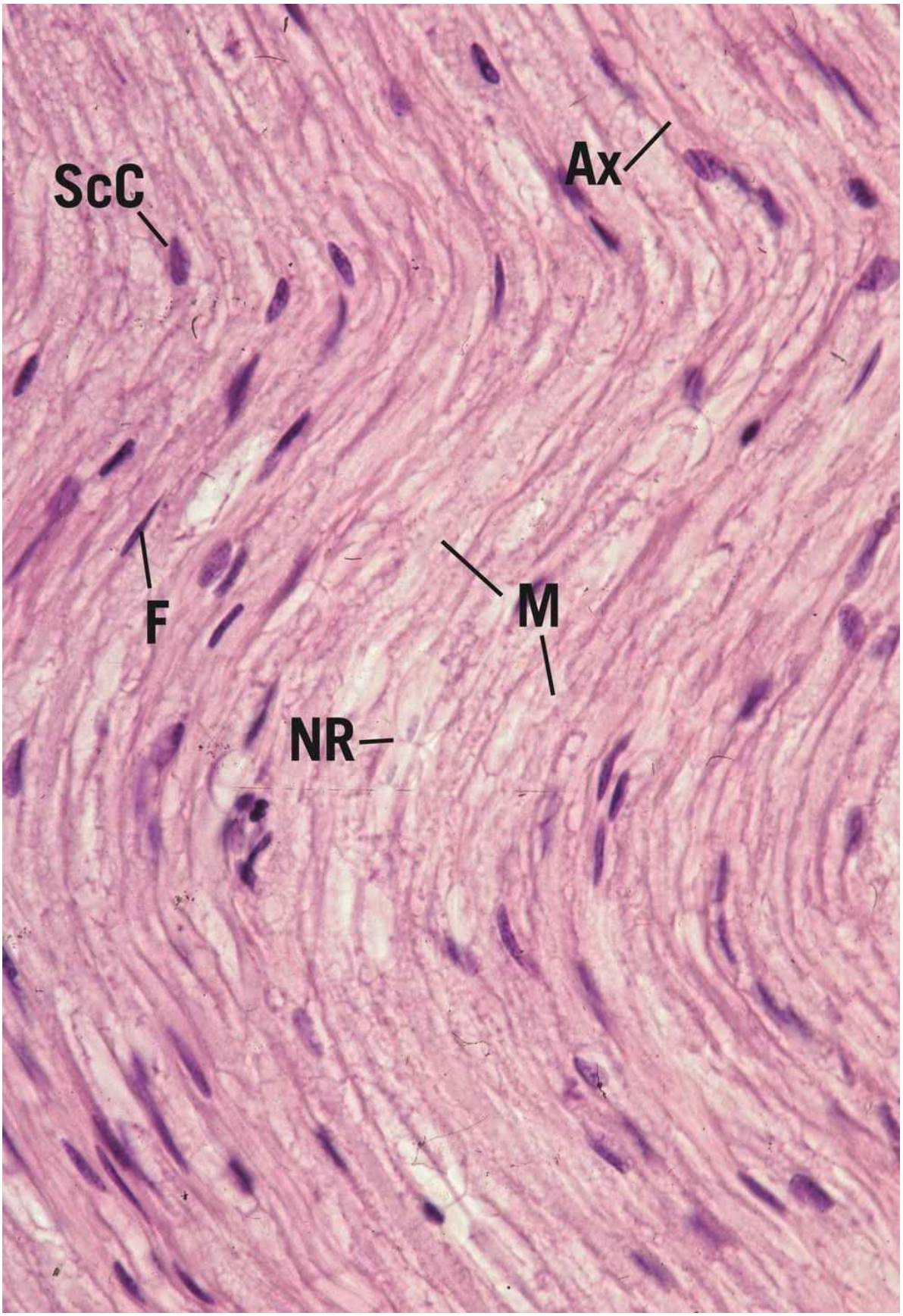
ScC
Ax
F
M
NR

FIGURE 2

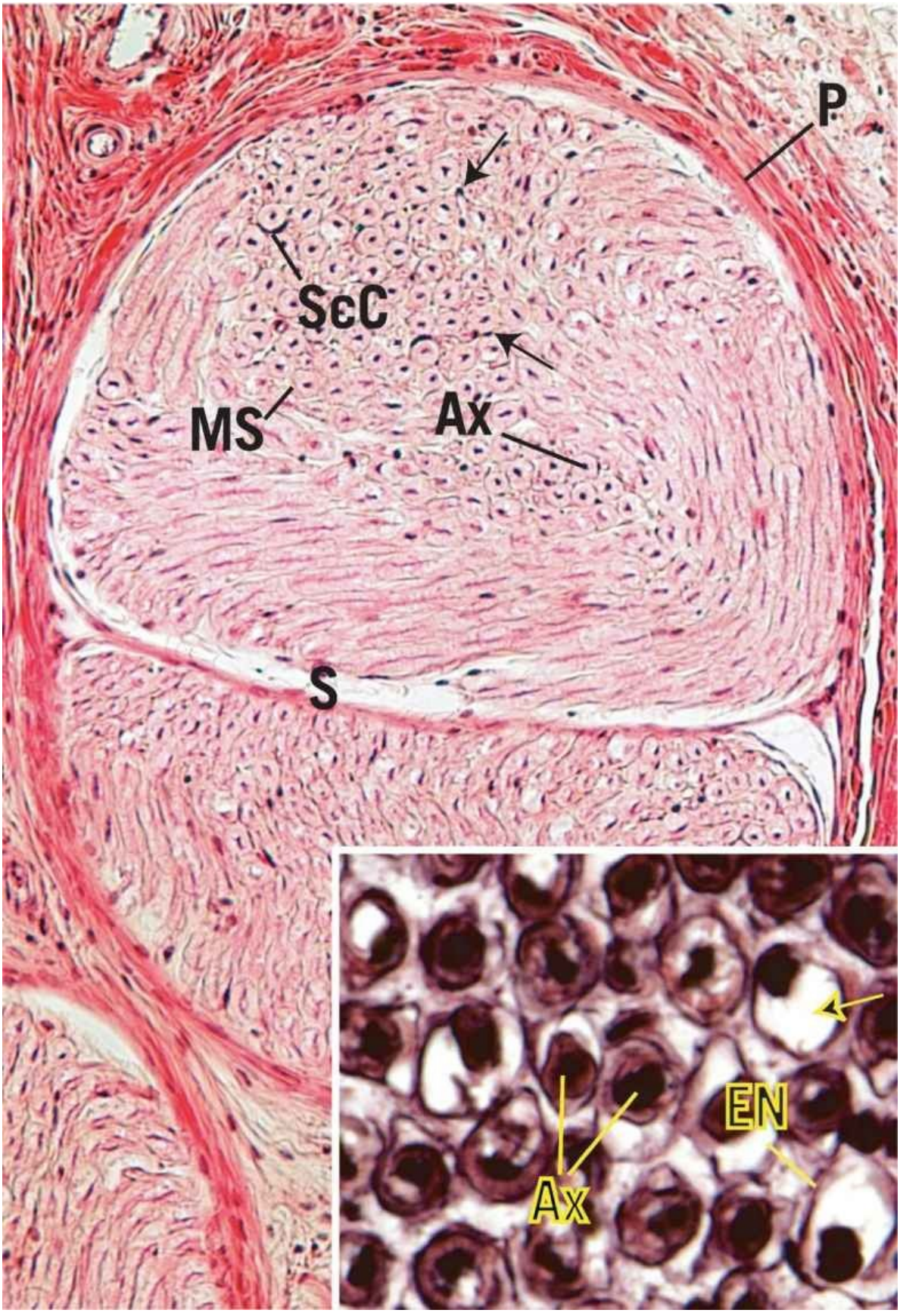
P
ScC
MS
Ax
S
EN
Ax

FIGURE 3

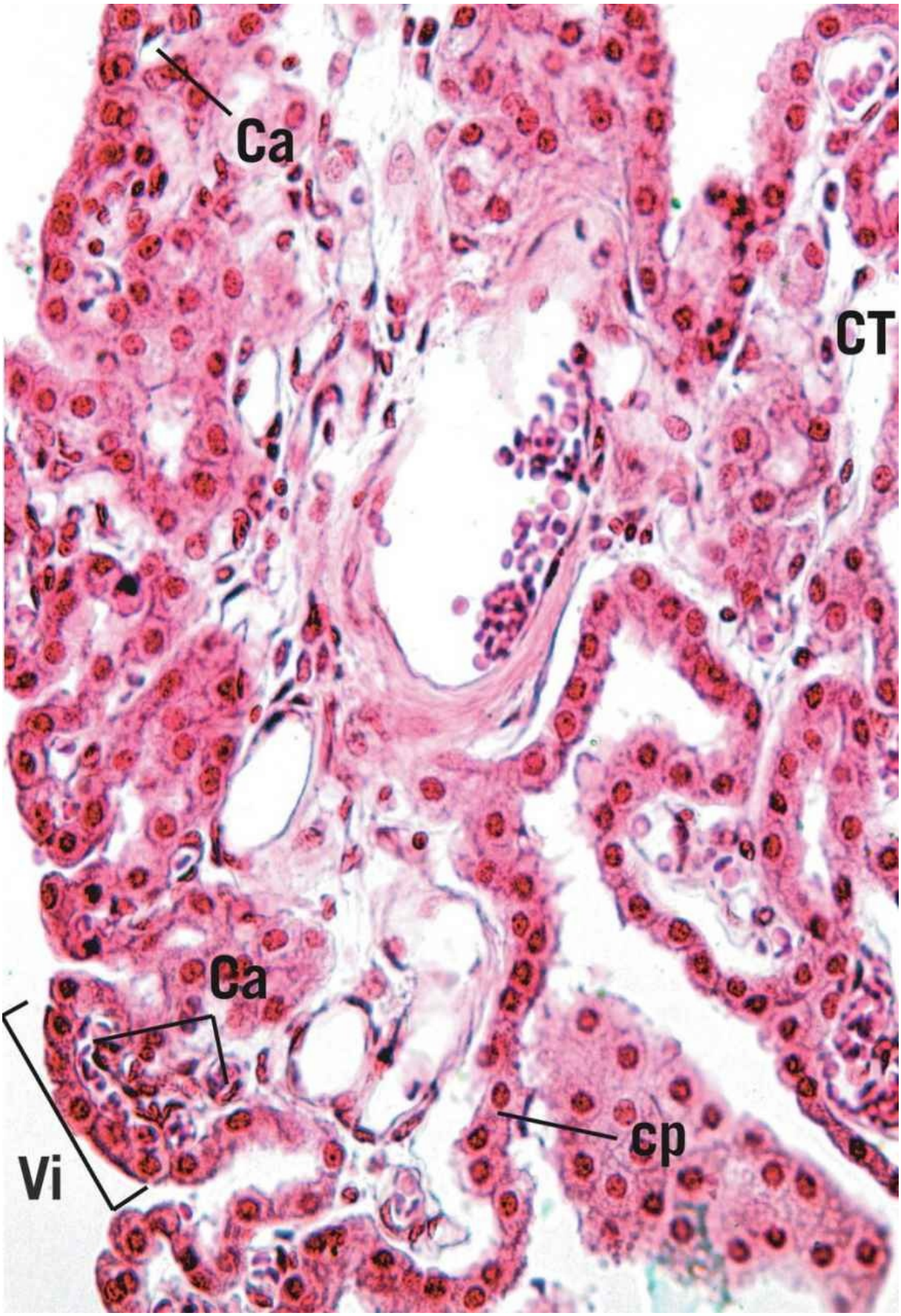
Ca
CT
Ca
Vi
cp

FIGURE 4

PLATE 7-6 Peripheral Nerve, Electron Microscopy

FIGURE 1 Peripheral nerve. x.s. Mouse. Electron microscopy. ×33,300.

This electron micrograph presents a cross section of three myelinated and several unmyelinated nerve fibers. Note that the **axons** (Ax) (although they may be the afferent fibers of pseudounipolar neurons) are surrounded by a thick **myelin sheath** (MS), peripheral to which is the bulk of the **Schwann cell cytoplasm** (ScC) housing **mitochondria** (m), **rough endoplasmic reticulum** (rER), and **pinocytotic vesicles** (PV). The Schwann cell is surrounded by a **basal lamina** (BL) isolating this cell from the **endoneurial connective tissue** (CT). The myelin sheath is derived from the plasma membrane of the Schwann cell, which presumably wraps spirally around the axon, resulting in the formation of an **external** (EM) and **internal** (IM) **mesaxon**. The **axolemma** (Al) is separated from the Schwann cell membrane by a narrow cleft, the periaxonal space. The axoplasm houses **mitochondria** (m) as well as **neurofilaments** (Nf) and **neurotubules** (Nt). Occasionally, the myelin wrapping is surrounded by Schwann cell cytoplasm on its outer and inner aspects, as in the nerve fiber in the upper right-hand corner. The **unmyelinated nerve fibers** (f) in the top of this electron micrograph display their relationship to the **Schwann cell** (ScC). The fibers are positioned in such a fashion that each lies in a complicated membrane-lined groove within the Schwann cell. Some fibers are situated superficially, whereas others are positioned more deeply within the grooves. However, a periaxonal (or peridendritic) space (*arrows*) is always present. **Mitochondria** (m), **neurofilaments** (Nf), and **neurotubules** (Nt) are also present. Note that the entire structure is surrounded by a **basal lamina** (BL), which covers but does not extend into the grooves (*arrowheads*) housing the nerve fibers. (Courtesy of Dr. J. Strum.)

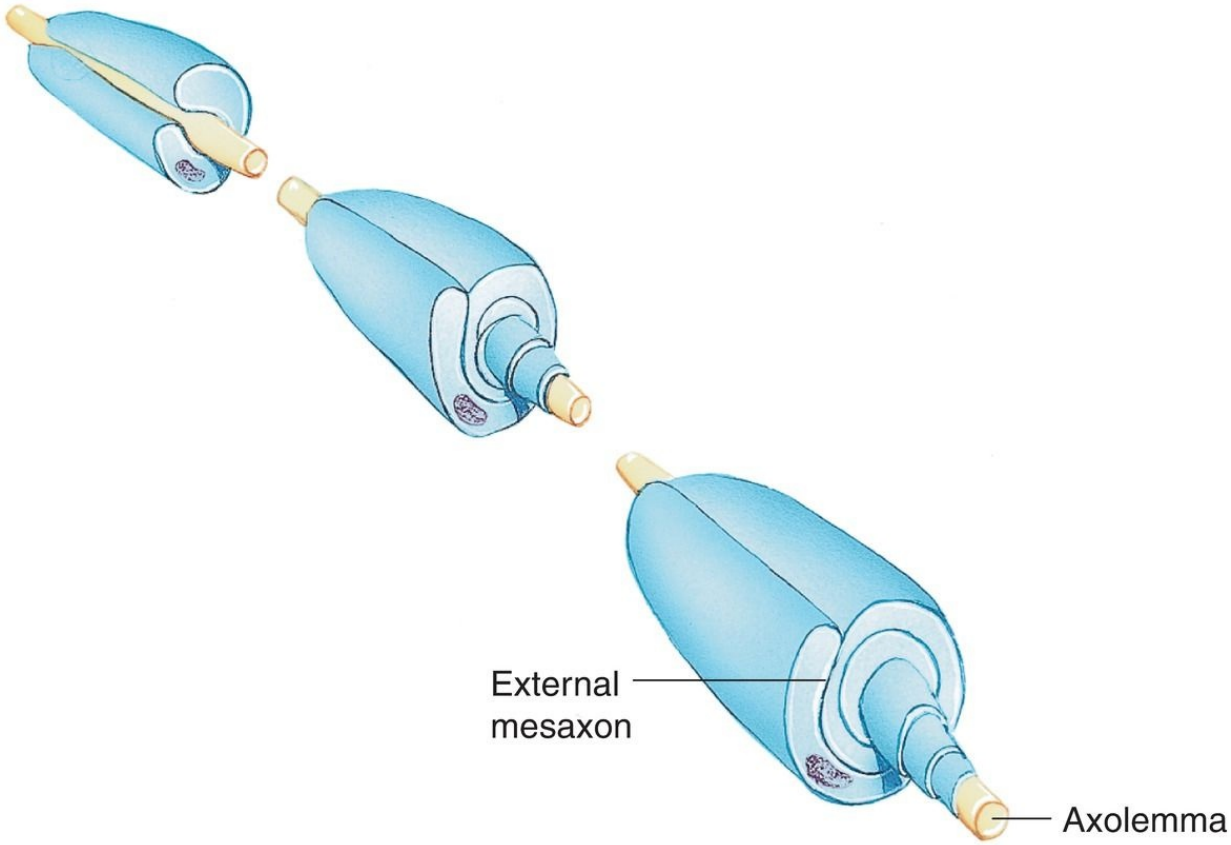

Myelination of nerve fiber

KEY

Al	axolemma	**EM**	external mesaxon	**Nf**	neurofilament
Ax	axon	**f**	nerve fiber	**Nt**	neurotubule
BL	basal lamina	**IM**	internal mesaxon	**PV**	pinocytotic vesicle
CT	endoneurial connective tissue	**m**	mitochondrion	**rER**	rough ER
		MS	myelin sheath	**ScC**	Schwann cell cytoplasm

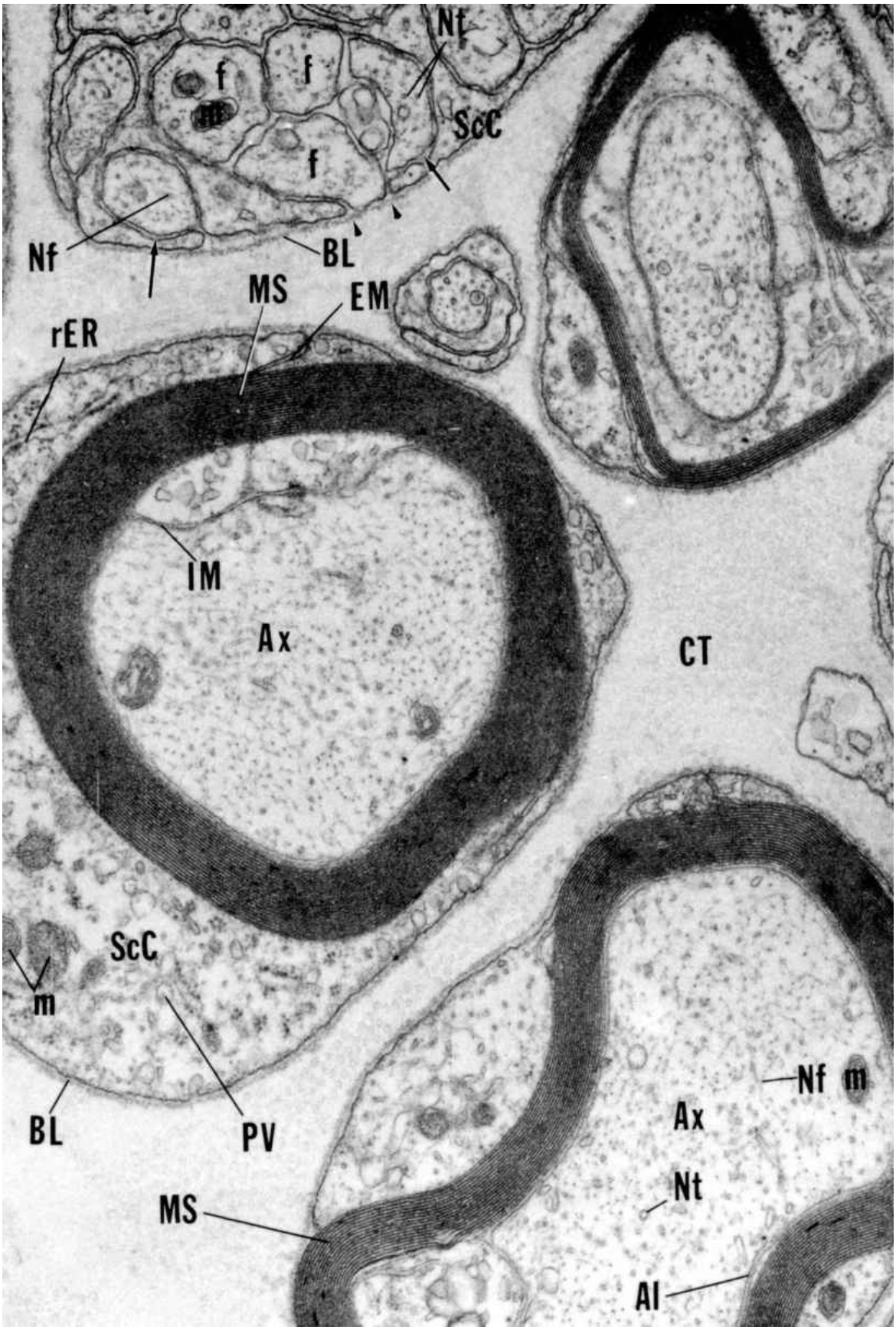
Nf
f
f
f
ScC
Nf
BL
MS
EM
rER
IM
Ax
CT
ScC
m
BL
PV
MS
Nf
m
Ax
Nt
Al

FIGURE 1

PLATE 7-7 Neuron Cell Body, Electron Microscopy

FIGURE 1 Neuron. Lateral descending nucleus. Electron microscopy. ×3,589.

The soma of this neuron presents a typical appearance. Note the large **nucleus** (N) and **nucleolus** (n) surrounded by a considerable amount of cytoplasm rich in organelles. Observe the extensive **Golgi apparatus** (GA), numerous **mitochondria** (m), and elements of rough endoplasmic reticulum, which extend into the **dendrites** (D). **Myelinated** (M) and **nonmyelinated** (nM) fibers are also present, as are synapses (*arrows*) along the cell surface. (From Meszler R, Auker C, Carpenter D. Fine structure and organization of the infrared receptor relay, the lateral descending nucleus of the trigeminal nerve in pit vipers. J Comp Neurol 1981;196:571–584.)

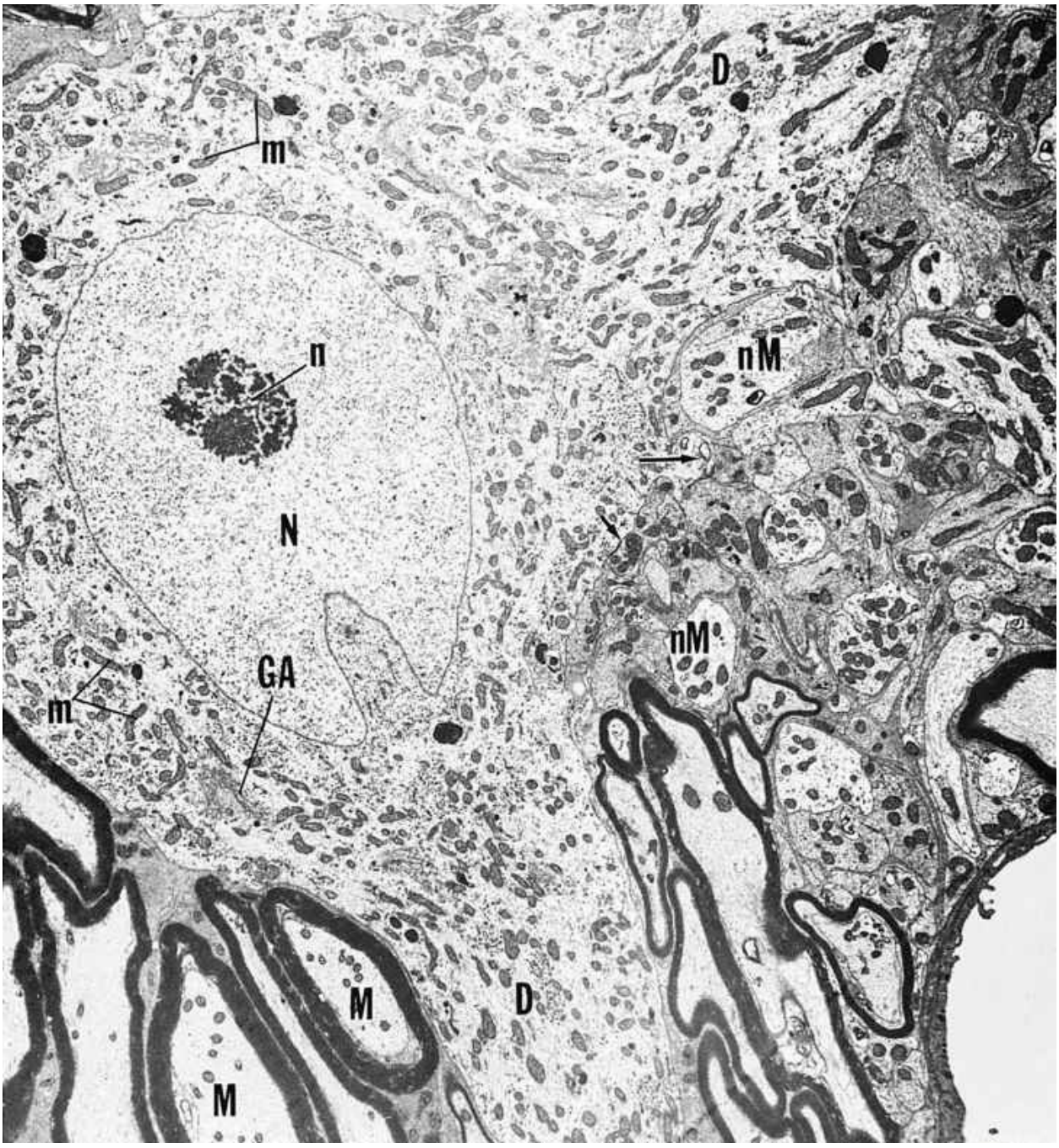

FIGURE 1

Selected Review of Histologic Images

REVIEW PLATE 7-1

FIGURE 1 Spinal cord. x.s. White and gray matter. Human. Paraffin section. ×132.

Note the numerous multipolar neuron **cell bodies** (CB) that occupy the **gray matter** (G) of the spinal cord. The boundary between the gray matter and the **white matter** (W) is demarcated by the three *asterisks*. The rich **vascular supply** (BV) is clearly evident.

FIGURE 2 Spinal cord. x.s. White and gray matter. Human. Paraffin section. ×270.

This is a higher magnification of the gray matter of the previous image clearly displaying some of the processes of the multipolar neuron with its large **nucleolus** (*arrow*) and the clearly evident **Nissl bodies** (NB). **Blood vessels** (BV) and **neuroglia cells** (Ng) are clearly evident. The fibrous network comprising the **neuropil** (Np) is well demonstrated.

FIGURE 3 Sympathetic ganglion. l.s. Human. Paraffin section. ×270.

Presynaptic axons from the lateral horns of the spinal cord enter the sympathetic ganglia to *synapse* there with the postganglionic sympathetic soma. The ganglia are encapsulated by a connective tissue that sends septa, carrying **blood vessels** (BV), into the ganglia. The cell bodies of these **multipolar neurons** (MN) are surrounded and protected by neuroectodermally derived **satellite cells** (Sc).

FIGURE 4 Sensory ganglion (dorsal root ganglion). l.s. Human. Paraffin section. ×270.

Sensory ganglia are **encapsulated** (Ca) structures that house the cell bodies of

unipolar (**pseudounipolar**) **neurons** (UN). Each soma, whose **nucleus** (Nu) and nucleolus are clearly evident, is surrounded by neuroectodermally derived **capsule cells** (Cc).

KEY

BV	blood vessel (vascular supply)	**G**	gray matter	**Sc**	satellite cell
Ca	capsule (encapsulated structure)	**MN**	multipolar neuron	**UN**	unipolar (pseudounipolar) neuron
CB	cell body	**NB**	Nissl body	**W**	white matter
Cc	capsule cell	**Ng**	neuroglial cell		
		Np	neuropil		
		Nu	nucleus		

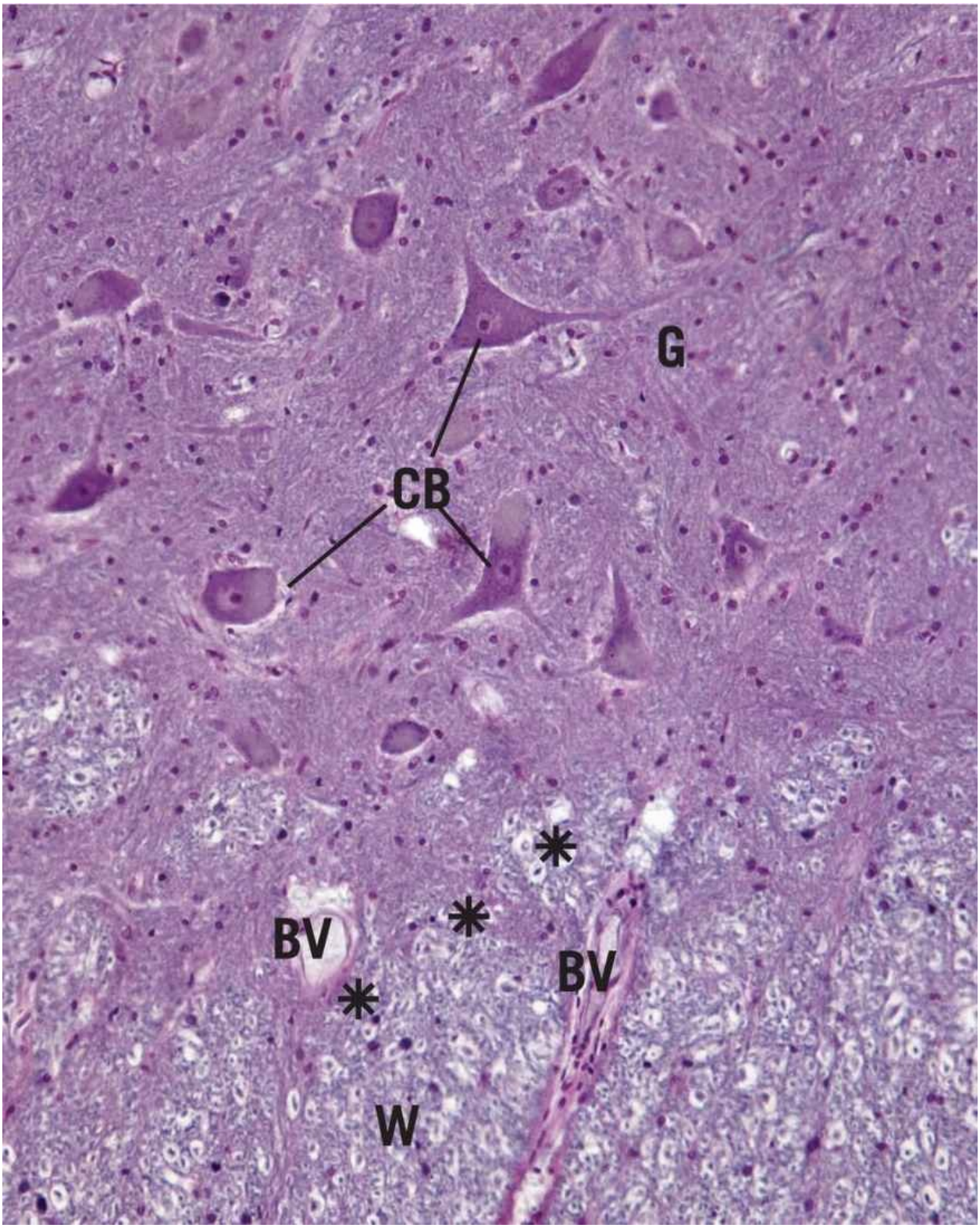

FIGURE 1

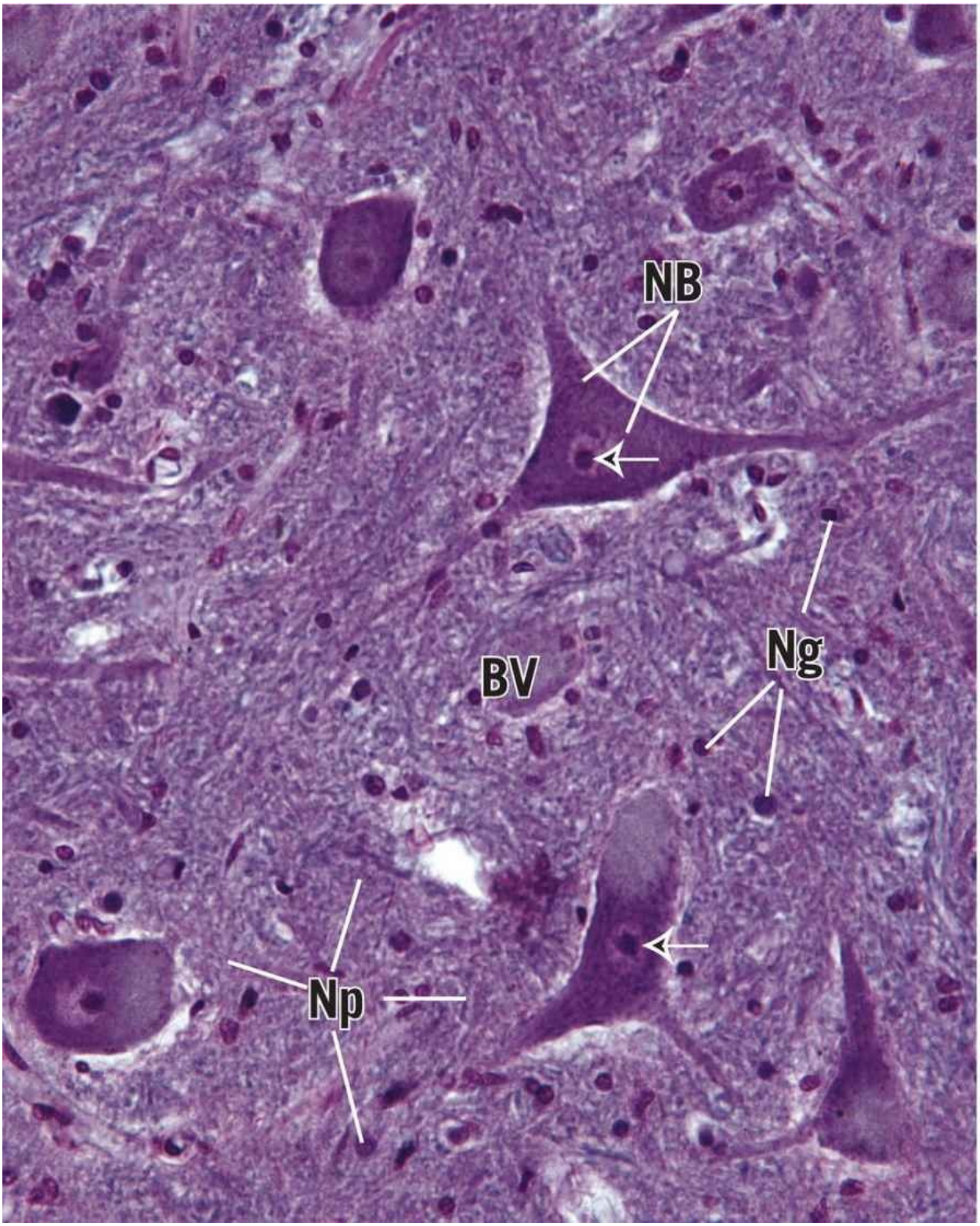

FIGURE 2

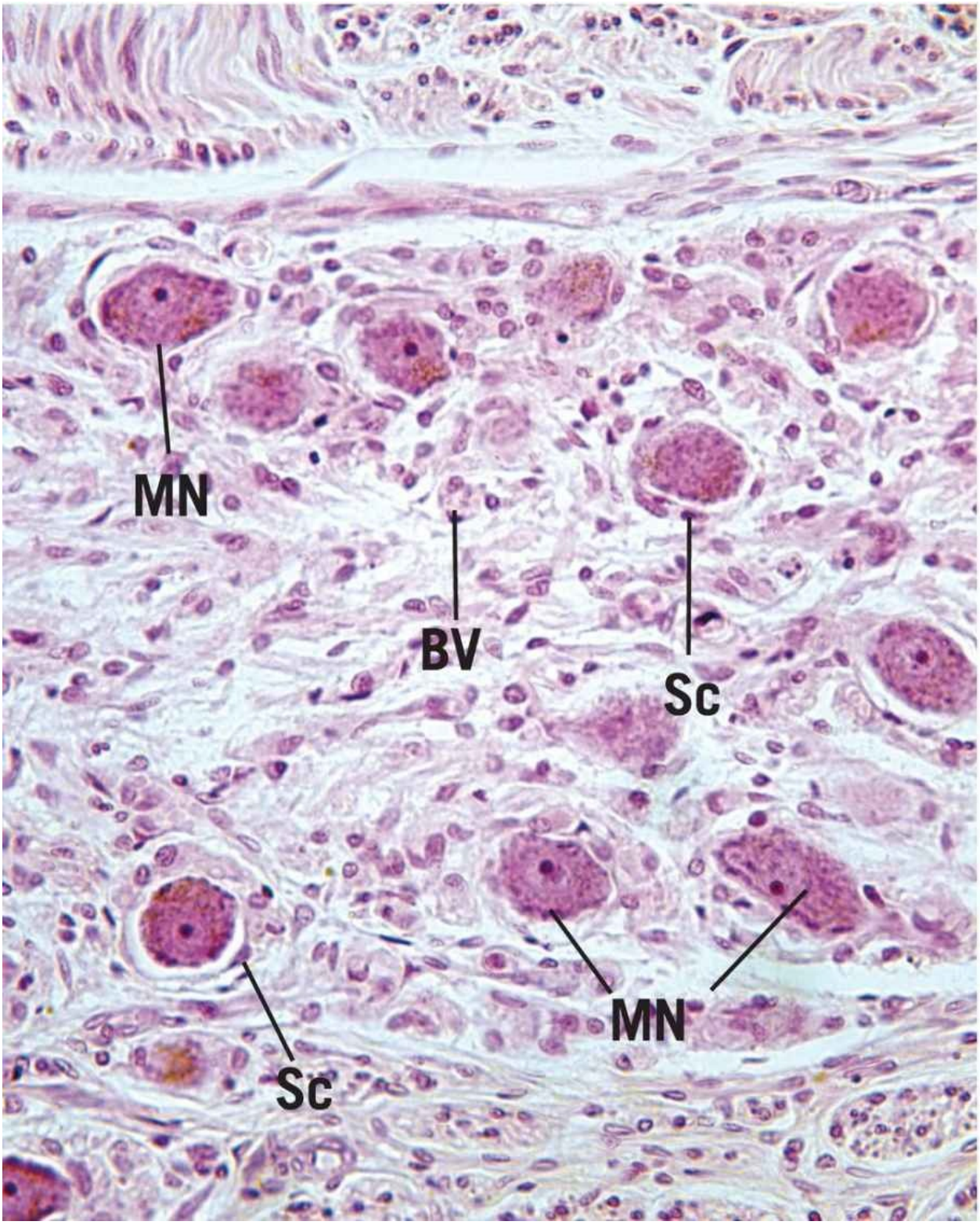

FIGURE 3

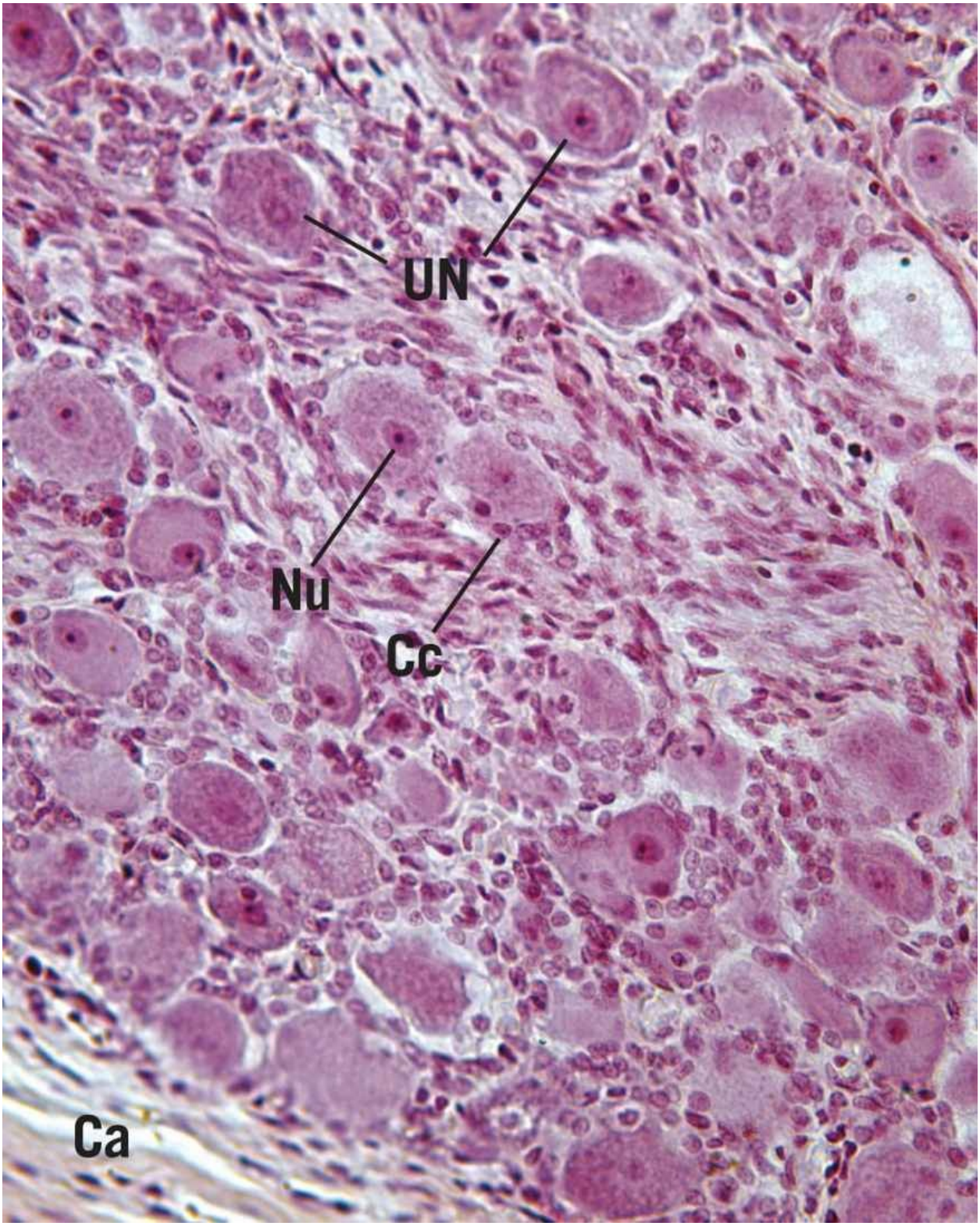

FIGURE 4

REVIEW PLATE 7-2

FIGURE 1 Peripheral nerve xs and ls. Human. Paraffin section. ×270.

This transverse section of a nerve fiber is composed of several fascicles, each surrounded by its **perineurium** (P). Because of the way that this particular fascicle was sectioned, some of its nerve fibers are cut in cross section (top left, bottom right, and bottom left), whereas the top right and central regions are sectioned longitudinally. Each fiber is surrounded by **Schwann cells** (*arrow* points to the nucleus of the cell). The center of the fiber houses the **axon** (A), which is surrounded by its **myelin sheath** (My). The longitudinally sectioned region of the fascicle displays the presence of **nodes of Ranvier** (NoR).

FIGURE 2 Peripheral nerve xs Human. Paraffin section. Silver stain. ×270.

The transverse section of this nerve fiber, stained with silver stain, presents regions of four fascicles, each surrounded by its own **perineurium** (P). Blood vessels are evident at the junction of the four fascicles (just below the letter P). The **axon** (*green arrow*) is surrounded by its **myelin sheath** (My).

FIGURE 3 Cerebellum. Human. Paraffin section. ×270.

Unlike the spinal cord, where the gray matter is surrounded by white matter, in the cerebellum, the gray matter surrounds the white matter. In this photomicrograph, only the gray matter with its three regions, outermost **molecular layer**, middle **Purkinje cell layer** (PC), and inner **granular layer** (GL) are presented. Note that the outermost aspect of the molecular layer is covered by the vascular **pia mater** (Pia), and its **blood vessels** (BV) penetrate the substance of the cerebellum. The molecular layer has two types of neurons, those in the superficial aspect, known as **stellate cells** (SC), and those in its deeper layer, known as **basket cells** (BC). The middle layer of the cerebellar gray matter is composed solely of **Purkinje cells** (PC), whose **dendritic tree**

(*arrows*) penetrates far into the molecular layer. The axon of the Purkinje cell enters the **granular layer** (GL) of the cerebellum.

FIGURE 4 Cerebellum. Human. Paraffin section. ×540.

This higher magnification of the Purkinje cell labeled in the previous photomicrograph displays its flask-shaped **cell body** (PC) with its large "owl eye–resembling" nucleus. **Basket cells** (BC) are shown to be multipolar neurons, and the **dendrites** of the Purkinje cells are indicated by the *arrows*. As in the previous photomicrograph, the rich **vascular supply** (BV) is quite evident. Granule cells of the **granular layer** (GL) resemble clusters of lymphocytes because of their dark, round nuclei. The clear areas among these clusters of granule cells are known as cerebellar islands, where dendrites of granule cells synapse with axons entering the region.

KEY

A	axon	**GL**	granular layer	**PC**	Purkinje cell (layer)
BC	basket cell	**My**	myelin sheath	**Pia**	pia mater
BV	blood vessel (vascular supply)	**NoR**	node of Ranvier	**SC**	stellate cell
		P	perineurium		

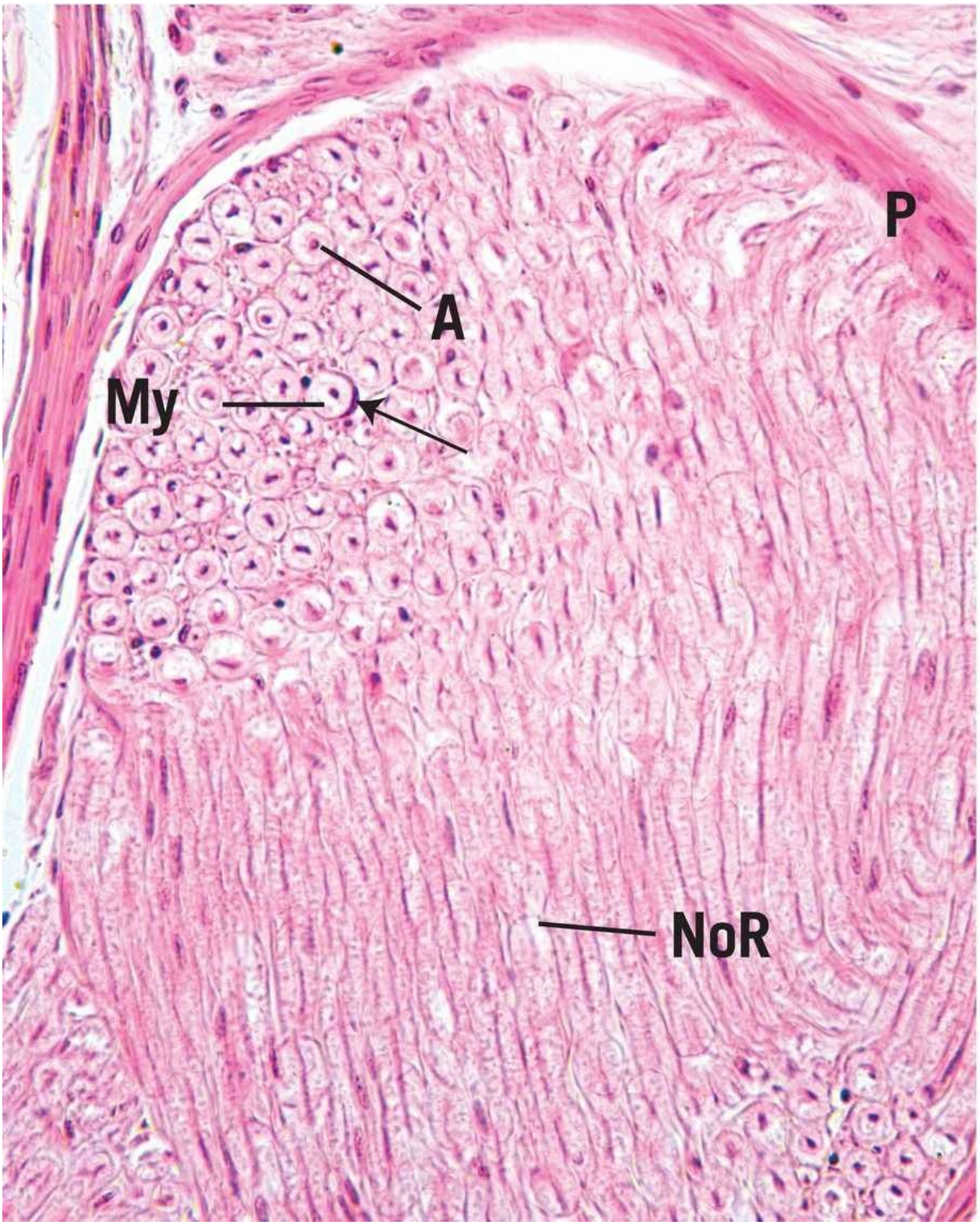

FIGURE 1

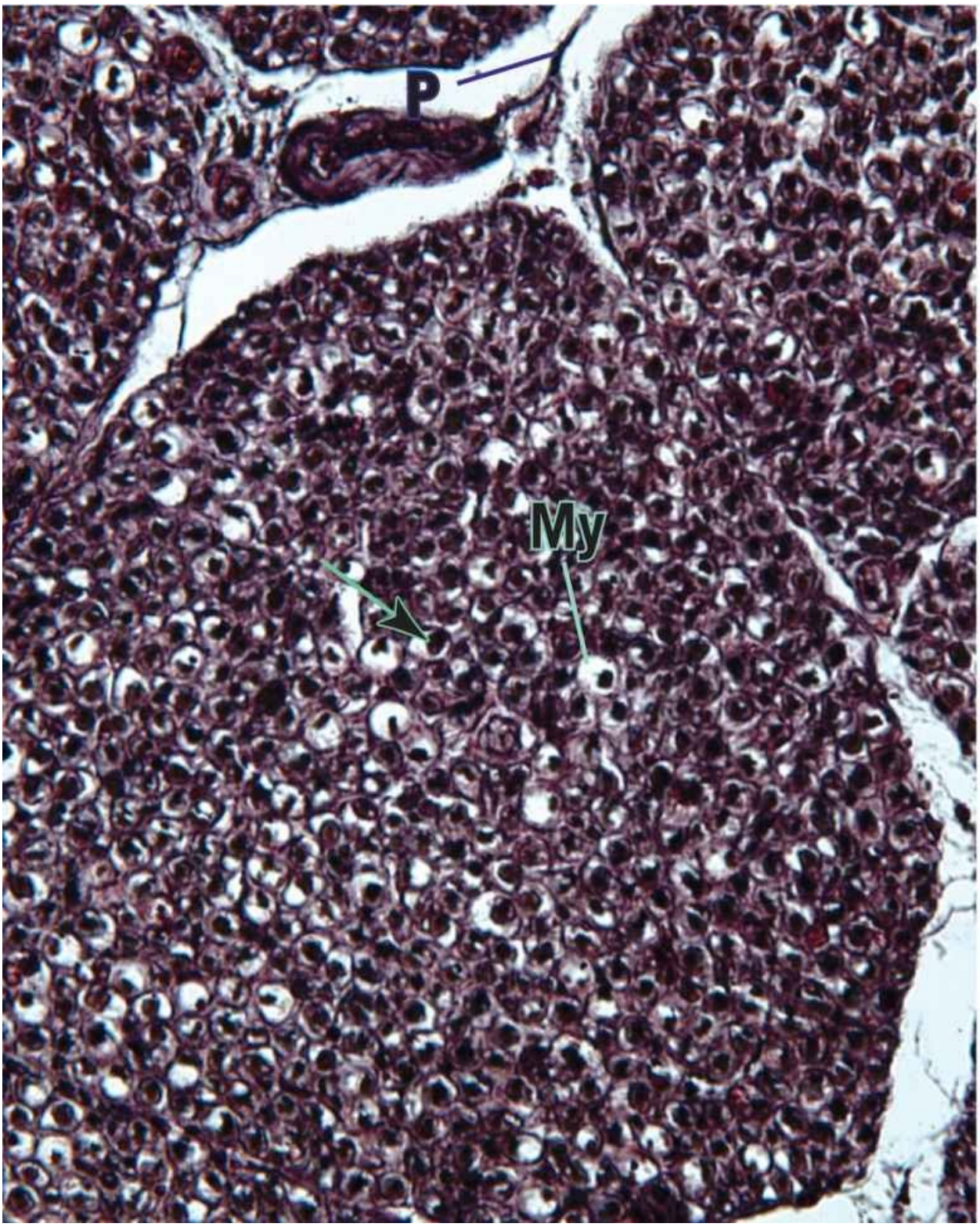

FIGURE 2

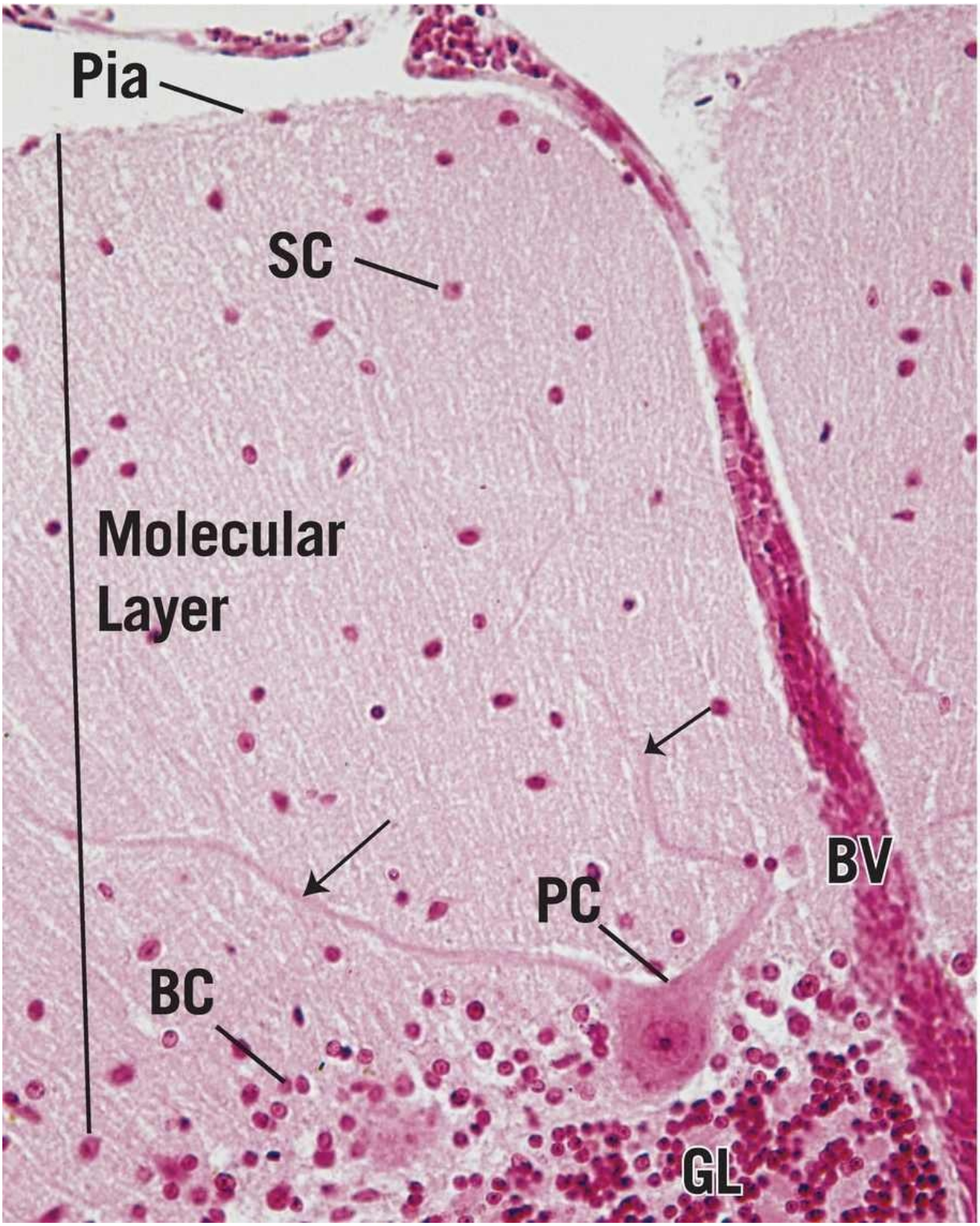

FIGURE 3

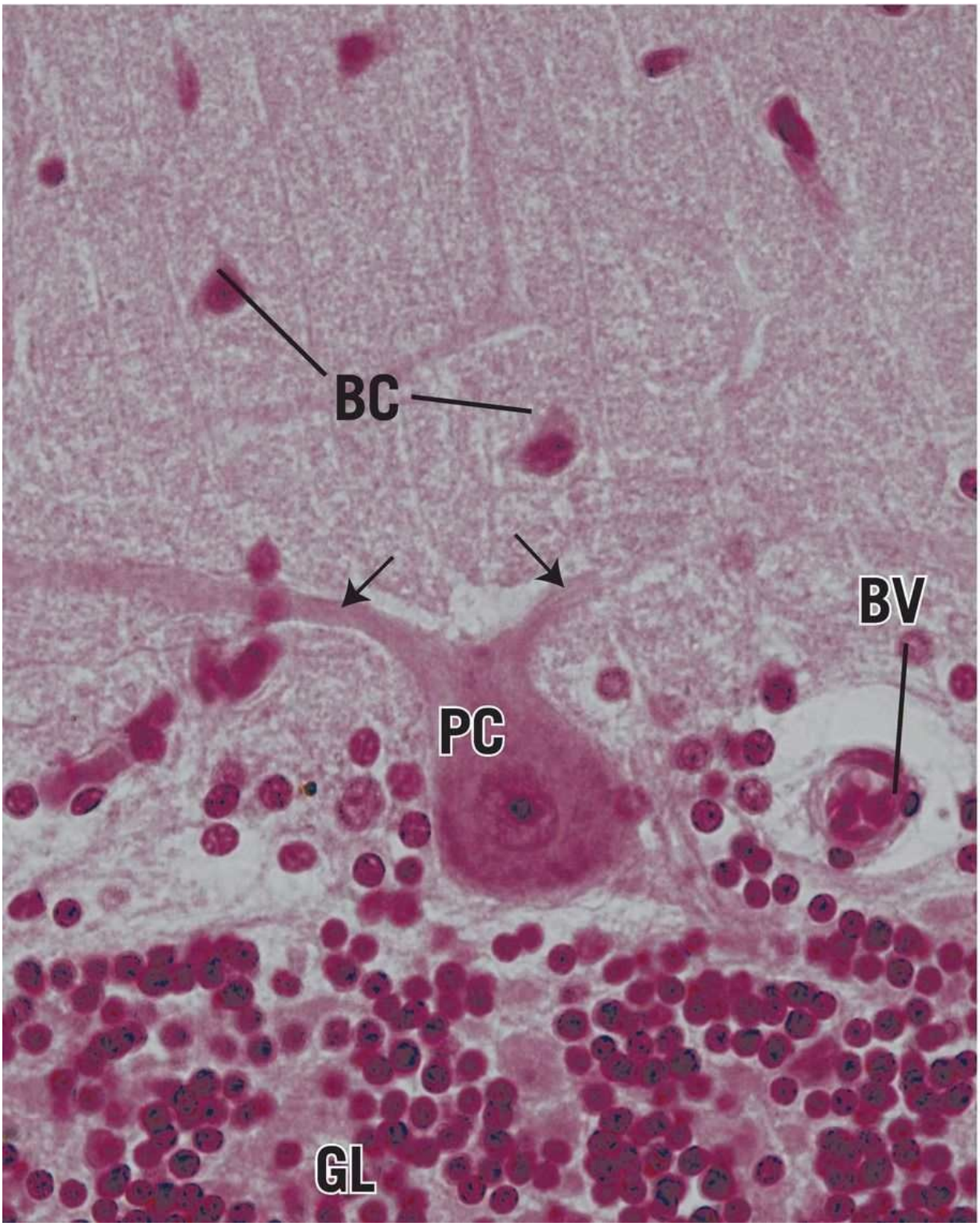

FIGURE 4

Summary of Histological Organization

I. SPINAL CORD

A. Gray Matter

The **gray matter**, centrally located and more or less in the shape of an H, has two **dorsal horns** and two **ventral horns**. Ventral horns display numerous **multipolar** (**motor**) **cell bodies**. The perikaryon possesses a large, clear **nucleus** and a dense **nucleolus**. Its cytoplasm is filled with clumps of basophilic **Nissl substance** (rough endoplasmic reticulum) that extends into **dendrites** but not into the **axon**. The origin of the axon is indicated by the **axon hillock** of the **soma**. Numerous small nuclei abound in the gray matter; they belong to the various **neuroglia**. The nerve fibers and neuroglial processes in the gray matter are referred to as the **neuropil**. The right and left halves of the gray matter are connected to each other by the **gray commissure**, which houses the **central canal** lined by simple cuboidal **ependymal cells**.

B. White Matter

The **white matter** of the spinal cord is peripherally located and consists of **ascending** and **descending fibers**. These fibers are mostly **myelinated** (by **oligodendroglia**), accounting for the coloration in live tissue. **Nuclei** noted in white matter belong to the various **neuroglia**.

C. Meninges

The **meninges** of the spinal cord form three layers. The most intimate layer is the **pia mater**, surrounded by the **arachnoid**, which, in turn, is invested by the thick, collagenous **dura mater**.

II. CEREBELLUM

A. Cortex

The **cortex** of the cerebellum consists of an outer **molecular layer** and an inner **granular layer** with a single layer of **Purkinje cells** interposed between them. The **perikaryons** of the molecular layer are small and relatively few in number. Most of the fibers are unmyelinated. **Purkinje cells** are easily distinguished by their location, large size, and extensive **dendritic arborization**. The **granular layer** displays crowded arrays of nuclei belonging to **granule cells** and intervening clear regions known as **glomeruli** (or **cerebellar islands**). These mainly represent areas of synapses on granule cell dendrites.

B. Medullary Substance

The **medullary substance** (internal white mass) is the region of **white matter** deep to the granular layer of the cerebellum, composed mostly of myelinated fibers and associated **neuroglial cells**.

III. CEREBRUM

A. Cortex

The **cerebral cortex** is composed of **gray matter**, mostly subdivided into six layers, with each housing neurons whose morphology is characteristic of that particular layer. The major neuronal types are **pyramidal cells**, **stellate** (**granule**) **cells**, **horizontal cells**, and **inverted** (**Martinotti**) **cells**. The following description refers to the **neocortex** and is presented from superficial to deep order. The first layer is just deep to the pia mater, whereas the sixth level is the deepest cortical layer, bordering the central white matter of the cerebrum.

1. Molecular Layer

Composed of **horizontal cells** and cell processes.

2. External Granular Layer

Consists mostly of **granule** (**stellate**) **cells**, tightly packed.

3. External Pyramidal Layer

Large **pyramidal cells** and **granule** (**stellate**) **cells**.

4. Internal Granular Layer

Closely packed **granule** (**stellate**) **cells**, most of which are small, although some are larger.

5. Internal Pyramidal Layer

Medium and large **pyramidal cells** constitute this layer.

6. Multiform Layer

Consisting of various cell shapes, many of which are fusiform. This layer also houses **Martinotti cells**.

B. White Matter

Deep to the cerebral cortex is the **subcortical white matter**, composed mostly of myelinated fibers and associated **neuroglial cells**.

IV. CHOROID PLEXUS

The **choroid plexus** consists of tufts of small vascular elements (derived from the pia-arachnoid) that are covered by **modified ependymal cells** (simple cuboidal in shape). These structures, located in the ventricles of the brain, are responsible for the formation of the **cerebrospinal fluid** (CSF).

V. DORSAL ROOT GANGLION (DRG)

A. Neurons

The **somata** of these cells are **pseudounipolar**, with large nuclei and nucleoli. Surrounding each soma are **capsule cells**, recognized by their small, round nuclei. **Fibroblasts** (satellite cells) are also evident. Synapses do not occur in the DRG.

B. Fibers

Fibers are mostly myelinated and travel in bundles through the DRG.

C. Connective Tissue

The DRG is surrounded by collagenous **connective tissue**, whose septa

penetrate the substance of the ganglion.

VI. PERIPHERAL NERVE

A. Longitudinal Section

The parallel fibers stain a pale pink with hematoxylin and eosin, although **Schwann cells** and occasional **fibroblast nuclei** are clearly evident. The most characteristic feature is the apparent wavy, zigzag course of the nerve fibers. At low magnification, the **perineurium** is clearly distinguishable, whereas at high magnification, the **nodes of Ranvier** may be recognizable.

B. Transverse Section

The most characteristic feature of transverse sections of nerve fibers is the numerous, small, irregular circles with a centrally located dot. Thin spokes appear to traverse the empty-looking space between the dot and the circumference of the circle. These represent the **neurolemma**, the extracted **myelin** (**myelin proteins**), and the central **axon**. Occasionally, crescent-shaped nuclei hug the myelin; these belong to **Schwann cells**. The **endoneurium** may show evidence of **nuclei** of **fibroblasts** also. At lower magnification, the **perineuria** of several fascicles of nerve fibers are clearly distinguishable. When stained with OsO_4, the **myelin sheath** stands out as dark, round structures with lightly staining centers.

CHAPTER 8

CIRCULATORY SYSTEM

CHAPTER OUTLINE

GRAPHICS

Graphic 8-1	Artery and Vein p. 212
Graphic 8-2	Capillary Types p. 213

TABLES

Table 8-1	Characteristics of the Different Types of Arteries p. 207
Table 8-2	Characteristics of the Different Types of Capillaries p. 209
Table 8-3	Characteristics of Veins p. 210

PLATES

Plate 8-1	Elastic Artery p. 214
Figure 1	Elastic artery l.s.
Figure 2	Elastic artery x.s.
Figure 3	Elastic artery x.s.
Figure 4	Elastic artery. Human x.s.
Plate 8-2	Muscular Artery, Vein p. 216
Figure 1	Artery and vein x.s.
Figure 2	Artery and vein. elastic stain x.s.
Figure 3	Artery x.s., elastic stain
Figure 4	Large vein. Human x.s.
Plate 8-3	Arterioles, Venules, Capillaries, Lymph Vessels p. 218
Figure 1	Arteriole and venule l.s.
Figure 2	Arteriole and venule x.s.
Figure 3	Capillary l.s.
Figure 4	Lymphatic vessel l.s.
Plate 8-4	Heart p. 220
Figure 1	Endocardium. Human
Figure 2	Purkinje fibers, iron hematoxylin
Figure 3	Heart valve l.s.
Plate 8-5	Capillary, Electron Microscopy (EM) p. 222
Figure 1	Continuous capillary x.s. (EM)
Plate 8-6	Freeze Etch, Fenestrated Capillary, Electron Microscopy (EM) p. 224
Figure 1	Fenestrated capillary, freeze fracture (EM)
Review Plate 8-1 p. 226	
Figure 1	Elastic artery. Aorta x.s. Human. Elastic stain. Paraffin section
Figure 2	Elastic artery. Aorta x.s. Human. Elastic stain. Paraffin section
Figure 3	Muscular artery. Human x.s. Elastic stain. Paraffin section
Figure 4	Medium-sized vein. Human x.s. Paraffin section
Review Plate 8-2 p. 228	
Figure 1	Arteriole and venule. Human x.s. Elastic stain. Paraffin section
Figure 2	Capillary. Cerebellum. Human. Paraffin section

The circulatory system is composed of two components: the blood vascular system (cardiovascular system) that transports blood and the lymphatic vascular system that collects and returns excess extracellular fluid (lymph) to the blood vascular system. Lymphoid tissue is presented in Chapter 9.

Blood Vascular System (Cardiovascular System)

The **blood vascular system (cardiovascular system)** consists of the heart and blood vessels and functions in propelling and transporting blood and its various constituents throughout the body.

- The heart, acting as a pump, forces blood at high pressure into large, elastic arteries that carry the blood away from the heart.
- These elastic arteries give way to increasingly smaller muscular arteries.
- Eventually, blood reaches extremely thin-walled vessels, capillaries, and small venules, where exchange of materials occurs. It is mostly here that certain cells, oxygen, nutrients, hormones, certain proteins, and additional materials leave the bloodstream, whereas carbon dioxide, waste products, certain cells, and various secretory products enter the bloodstream.
- **Capillary beds**, except those of the glomerulus, which are drained by arterioles, are drained by the venous components of the circulatory system, which return blood to the heart.

The blood vascular system is subdivided into the pulmonary and systemic circuits, which originate from the right and left sides of the heart, respectively. The **pulmonary circuit** takes oxygen-poor blood to the lungs to become oxygenated and returns it to the left side of the heart. The oxygen-rich blood is propelled via the **systemic circuit** to the remainder of the body to be returned to the right side of the heart, completing the cycle.

Heart

The heart is a four-chambered organ composed of two atria and two ventricles. The **atria**, subsequent to receiving blood from the pulmonary veins, venae cavae, and coronary sinus, discharge it into the ventricles. Contractions of the **ventricles** then propel the blood from the right ventricle into the pulmonary trunk for distribution to the lungs and from the left ventricle into the aorta for distribution to the remainder of the body. Although the walls of the ventricles are thicker than those of the atria, these chambers possess common characteristics in that they are composed of three layers: epicardium, myocardium, and endocardium.

- **Epicardium**, the outermost layer, is composed of a simple squamous mesothelium (epithelium) deep to which is a fibroelastic connective tissue.

The deepest aspect of the epicardium is composed of adipose tissue that houses nerves and the coronary vessels.

- Most of the wall of the heart is composed of **myocardium**, consisting of bundles of cardiac muscle fibers that are attached to the thick collagenous connective tissue skeleton of the heart.
- The **endocardium** forms the lining of the atria and ventricles and is composed of a simple squamous endothelium as well as a subendothelial fibroelastic connective tissue. The endocardium participates in the formation of the **heart valves**, which control the direction of blood flow through the heart.

Additionally, some cardiac muscle fibers are modified and specialized to regulate the sequence of atrial and ventricular contractions. These are the sinoatrial and atrioventricular nodes and the bundle of His and Purkinje fibers.

- The **sinoatrial node** (**SA node**), the pacemaker of the heart that establishes a pumping rate of 70 to 80 per minute, is located at the junction of the superior vena cava and the right atrium.
- Impulses generated at this point are conducted to the **atrioventricular node** (**AV node**), which is located on the medial wall of the right ventricle near the tricuspid valve, as well as to the atrial myocardium.
- Arising from the AV node is the **bundle of His**, which bifurcates in the septum membranaceum to serve both ventricles.
- As these fibers reach the subendocardium, they ramify and are known as **Purkinje fibers**, which eventually merge with and become indistinguishable from cells of the myocardium. The inherent rhythm of the SA node is modulated by the autonomic nervous system, in that preganglionic parasympathetic nerve fibers derived from the vagus nerve synapse on postganglionic parasympathetic neurons (located in small ganglia) whose postganglionic parasympathetic fibers decrease the rate of the heart beat, whereas postganglionic nerve fibers derived from sympathetic ganglia increase it.

Arteries

Arteries, by definition, conduct blood away from the heart and may be classified into three categories: elastic (also known as conducting or large), muscular (also known as distributing or medium), and arterioles (see Graphic 8-1).

- **Elastic arteries**, such as the aorta, receive blood directly from the heart and consequently are the largest of the arteries.
- **Muscular arteries** distribute blood to various organs, whereas **arterioles** regulate blood pressure and are responsible for the distribution of blood to capillary beds via vasoconstriction and vasodilatation of their walls.

Blood vessels, including all arteries, are composed of three concentric layers: tunica intima, tunica media, and tunica adventitia.

- The **tunica intima** is composed of a continuous sheet of simple squamous endothelial cells lining the lumen and of various amounts of subendothelial connective tissue.
- The **tunica media**, usually the thickest of the three layers, is composed of circularly arranged smooth muscle cells and fibroelastic connective tissue, whose elastic content increases greatly with the size of the vessel.
- The **tunica adventitia** is the outermost layer of the vessel wall, consisting of fibroelastic connective tissue. In larger vessels, the tunica adventitia houses **vasa vasorum**, small blood vessels that supply the tunica adventitia and media of that vessel.

Veins

Veins conduct blood away from body tissues and back to the heart (see Graphic 8-1). Generally, the diameters of veins are larger than those of corresponding arteries; however, veins are thinner walled, since they do not bear high blood pressures. Veins also possess three concentric, more or less definite layers: **tunica intima**, **tunica media**, and **tunica adventitia**. Furthermore, veins have fewer layers of smooth muscle cells in their tunica media than do arteries. Finally, many veins possess valves that act to prevent regurgitation of blood. Three categories of veins exist: **small**, **medium**, and **large**. The smallest veins, frequently referred to as **venules**, are also responsible for the exchange of materials. Moreover, **vasodilator substances**, such as **serotonin** and **histamine**, appear to act on small venules, causing them to become “leaky” by increasing the intercellular distances between the membranes of contiguous endothelial cells. Most such intercellular gaps occur in small venules rather than in capillaries.

Capillaries

Capillaries usually form thin-walled networks that are supplied by arterioles and metarterioles and drained by venules (see Graphic 8-2). Frequently, capillary networks may be bypassed by specialized vessels called **arteriovenous anastomoses**, interposed between the arterial and venous systems. Capillaries are composed of highly attenuated **endothelial cells** that form narrow vascular channels 8 to 10 μm in diameter and are usually less than 1 mm long. Associated with capillaries are **basal laminae** and **pericytes**, but the capillary possesses no smooth muscle cells. Therefore, capillaries do not exhibit vasomotor activities. Control of blood flow into a capillary bed is established at the sites where individual capillaries arise from **terminal arterioles** or metarterioles and is accomplished by smooth muscle cells known as **precapillary sphincters**. The presence of **metarterioles** and **thoroughfare channels** permits the maintenance of an adequate blood supply during reduced flow through a capillary bed (see Graphic 8-2). Based on fine structural characteristics, three types of capillaries are recognized: fenestrated, continuous, and discontinuous (see Graphic 8-2).

- **Fenestrated capillaries** possess numerous pores, usually bridged by diaphragms, through which material may enter or leave the capillary lumen.
- **Continuous capillaries** are devoid of pores, and material must traverse the endothelial cell either via pinocytotic vesicles or between endothelial cell junctions. In certain areas of the body (brain, thymus, testes), however, fasciae occludentes formed by contiguous endothelial cells prevent the escape or entry of material through intercellular spaces forming *blood-tissue barriers*.
- **Discontinuous capillaries** (**sinusoids**) are tortuous and possess large lumina. Their endothelial cells present large fenestrae and intercellular spaces. Moreover, their basal lamina is not continuous. Frequently, macrophages are associated with discontinuous capillaries.

Some authors recognize sinusoids, venous sinusoids, and sinusoidal capillaries in place of discontinuous capillaries.

Lymph Vascular System

Excess extracellular fluid, which does not enter the venous return system at the level of the capillary beds or venules, gains entry into **lymphatic capillaries**, blindly ending thin vessels of the lymph vascular system. Subsequent to passing through chains of lymph nodes and larger lymph vessels, the fluid known as lymph enters the blood vascular system at the root of the neck.

Histophysiology

I. BLOOD VASCULAR SYSTEM

A. Heart

The **heart** is a muscular pump that propels blood at high pressure, via elastic arteries, to the lungs (**pulmonary circuit**) for oxygenation and via the aorta (**systemic circuit**) for distribution of oxygenated blood to the tissues of the body. The cardiac muscle cells of the heart possess gap junctions at the intercalated discs that permit the movement of ions and very small molecules from one cell to the next. It is important to realize that the cardiac muscle cells of the atria do not come into contact with the cardiac muscle cells of the ventricles but are separated from one another by fibrous connective tissue elements.

1. Generation and Conduction of Impulse

The **sinoatrial node** (**SA node**) of the heart generates impulses that result in the contraction of the atrial muscles; blood from the atria then enters the ventricles. The impulse is then transmitted to the **atrioventricular node** (**AV node**) via the atrioventricular bundle.

The **atrioventricular bundle** (**of His**) arises from the AV node and travels in the interventricular septum, where it subdivides to form the Purkinje fibers. The **Purkinje fibers** deliver the impulse to the cardiac muscle cells of the ventricles that contract to pump the blood from the right ventricle into the pulmonary trunk and from the left ventricle into the aorta.

This arrangement of the cardiac myocytes as well as the ability of the atrioventricular bundle to hold up the impulse arriving from the SA node prevent simultaneous contraction of the atria and ventricles. Instead they permit the contraction of the atria first, followed after a time lag, by contraction of the ventricles. In this fashion, blood from the atria can enter the ventricles, and, once the ventricles are filled, they contract and propel the blood into the systemic and pulmonary circuits.

The cardiac muscle cells, especially those of the atria and of the interventricular septum, manufacture and store a hormone known as **atrial natriuretic peptide**. Cardiac muscle cells of the ventricles also manufacture and store a hormone, known as **B-type natriuretic peptide**. Both of these hormones

have similar functions, in that they decrease blood volume, thereby reducing blood pressure.

2. Valves

Atrioventricular valves between the atria and ventricles prevent regurgitation of blood into the atria. Similarly, **semilunar valves** located in the pulmonary trunk and the aorta prevent regurgitation of blood from these vessels back into their respective ventricles. The closing of these valves is responsible for the sounds associated with the heartbeat.

B. Arteries

Arteries are classified into three types: elastic, muscular, and arterioles. Capillaries, whose walls do not have a smooth muscle tunic, arise from the terminal ends of arterioles (Table 8-1).

Table 8-1 Characteristics of the Different Types of Arteries

Artery	Tunica Intima	Tunica Media	Tunica Adventitia
Elastic arteries (conducting) (e.g., aorta, pulmonary trunk)	Endothelium (containing Weibel-Palade bodies), basal lamina, subendothelial layer, incomplete internal elastic lamina	Layers of smooth muscle cells interspersed with 40–70 fenestrated elastic membranes, thin incomplete external elastic lamina, vasa vasorum	Thin layer of fibroelastic CT, limited vasa vasorum, lymphatic vessels, nerve fibers
Muscular arteries (distributing) (e.g., carotid and femoral arteries)	Endothelium (containing Weibel-Palade bodies), basal lamina, subendothelial layer, thick internal elastic lamina	~40 layers of smooth muscle cells, thick external elastic lamina, relatively little additional elastic tissue	Thin layer of fibroelastic CT, limited vasa vasorum, lymphatic vessels, nerve fibers
Arterioles	Endothelium (containing Weibel-Palade bodies), basal lamina, subendothelial layer, internal elastic lamina mostly replaced by elastic fibers	1–2 layers of smooth muscle cells	Ill-defined sheath of loose connective tissue (CT), nerve fibers
Metarterioles	Endothelium and basal lamina	Precapillary sphincter formed by smooth muscle cells	Sparse loose connective tissue

1. Elastic Arteries

Elastic arteries are the largest of the arteries. Since they arise directly from the heart, they are subject to cyclic changes of blood pressure, high as the ventricles pump blood into their lumina, and low between the emptying of these chambers. To compensate for these intermittent pressure alterations, an abundance of elastic fibers are located in the walls of these vessels. These elastic fibers not only provide structural stability and permit distention of the elastic arteries but also assist in the maintenance of blood pressure in between heartbeats. The tunica

adventitia of these vessels is much thinner than one would expect; however, it is well supplied with vasa vasorum. Because the elastic laminae of the fenestrated membranes have numerous openings, the nutrients delivered by the vasa vasorum have good access into the tunica media.

2. Muscular Arteries

Muscular arteries constitute most of the named arteries of the body. Their tunicae intimae possess well-developed internal elastic laminae. Their tunica media is composed mostly of many layers of smooth muscle cells, and its outer boundary in larger muscular arteries has an external elastic lamina. The tunica adventitia of muscular arteries is also well supplied by **vasa vasorum** and nerve fibers.

3. Arterioles

Arterioles are the smallest arteries and are responsible for regulating blood pressure. Their tunica intima is composed of an endothelium with a slight amount of subendothelial connective tissue. Their tunica media is composed of a few layers of smooth muscle cells, but in small arterioles, it is reduced to a single smooth muscle cell layer. The tunica adventitia is also slight with occasional fibroblasts. Arterioles usually provide smaller branches that become **metarterioles**, which are characterized by the presence of incomplete rings of smooth muscle cells (**precapillary sphincters**) that encircle the origins of the capillaries. Metarterioles form the arterial (proximal) end of a **central channel**, and they are responsible for delivering blood into the capillary bed. The venous (distal) end of the central channel, known as a **thoroughfare channel**, is responsible for draining blood from the capillary bed and delivering it into venules. Contraction of precapillary sphincters of the metarteriole shunts the blood into the **thoroughfare channel** and from there into the venule; this way, the blood bypasses the capillary bed (see Graphic 8-2). **Arteriovenous anastomoses** are direct connections between arteries and venules, and they also function in having blood bypass the capillary bed. These shunts function in **thermoregulation** and blood pressure control.

a. Endothelial cells function in formation of a selectively permeable membrane, vasoconstriction, vasodilation, initiation of coagulation, facilitation of transepithelial migration of inflammatory cells, angiogenesis, as well as synthesis of growth factors, modifying angiotensin I to form angiotensin II, by the angiotensin-converting enzyme that is present on the lumina aspect of the endothelial cells plasmalemma (angiotensin II is a powerful vasoconstrictor). Endothelial cells also function in the oxidation of lipoproteins.

b. Vasoconstriction is due not only to the action of sympathetic nerve fibers that act on the smooth muscles of the tunica media but also to the pharmacologic agent **endothelin 1**, produced and released by endothelial cells of blood vessels. Additionally, **antidiuretic hormone** (ADH, vasopressin) released by the posterior pituitary functions in vasoconstriction.

c. Vasodilation is accomplished by parasympathetic nerve fibers in an indirect fashion. Instead of acting on smooth muscle cells, acetylcholine, released by the nerve end-foot, is bound to receptors on the endothelial cells, inducing them to release **nitric oxide** (**NO**), previously known as endothelial-derived releasing factor (EDRF). Nitric oxide acts on the cGMP system of the smooth muscle cells, causing their relaxation. Additionally, endothelial cells can produce **prostacyclins**, pharmacologic agents that induce the cAMP second messenger pathway in smooth muscle cells, effecting their relaxation.

d. If blood clotting is necessary, endothelial cells stop producing inhibitors of coagulation and instead release **tissue factor** (also known as **thromboplastin**), an agent that facilitates entry into the common pathway of **blood coagulation**, and **von Willebrand's factor**, which activates and facilitates the adhesion of platelets to the exposed laminin and collagens and induces them to release ADP and thrombospondin, which encourages their adhesion to each other.

When inflammatory cells have to leave the blood stream to enter the connective tissue spaces, endothelial cells express on their luminal plasma membranes **E-selectins**. These signaling molecules are recognized by carbohydrate ligands on the surface of the inflammatory cells, triggering their **epithelial transmigration**.

e. Angiogenesis occurs in adult tissues in response to repair of damaged vessels, establishment of new vessels in repairing injuries, formation of new vessels subsequent to menstruation, formation of the corpus luteum, as well as in response to tumor formation. New vessels arise from existing vessels due to the interactions of various signaling molecules, such as angiopoietins 1 and 2, with specific receptors on endothelial cells that induce mitotic activity in preexisting endothelial cells and recruit smooth muscle cells to form the tunica media of the developing vessels.

f. Endothelial cells also **synthesize growth factors** such as various colony-stimulating factors, which induce cells of blood lineage to undergo mitosis and produce various blood cells, and growth inhibitors, such as transforming growth

factor-β. As indicated above, endothelial cells convert angiotensin I to angiotensin II, a powerful smooth muscle contractant and inducer of aldosterone release by the suprarenal cortex. Endothelial cells also oxidize high cholesterol containing low-density lipoproteins and very low-density lipoproteins, so that the oxidized by-product can be phagoytosed by macrophages.

C. Capillaries

Capillaries are very small vessels that consist of a single layer of endothelial cells surrounded by a basal lamina and occasional **pericytes**. These vessels exhibit **selective permeability,** and they, along with venules, are responsible for the exchange of gases, metabolites, and other substances between the blood stream and the tissues of the body. There are three types of capillaries: continuous, fenestrated, and sinusoidal (Table 8-2).

Table 8-2 Characteristics of the Different Types of Capillaries

Characteristics	Continuous Capillaries	Fenestrated Capillaries	Sinusoidal Capillaries
Location	CT, muscle, nerve tissue; modified in brain tissue	Endocrine glands, pancreas, intestines	Bone marrow, spleen, liver, lymph nodes, certain endocrine glands
Diameter	Smallest diameter	Intermediate diameter	Largest diameter
Endothelium	Forms tight junctions at marginal fold with itself or adjacent cells	Forms tight junctions at marginal fold with itself or adjacent cells	Frequently the endothelium and basal lamina are discontinuous
Fenestrae	Not present	Present	Present in addition to gaps

CT, connective tissue.

1. Capillary Types

Continuous capillaries lack fenestrae, display only occasional pinocytotic vesicles, and possess a continuous basal lamina. They are present in regions such as peripheral nerve fibers, skeletal muscle, lungs, and thymus.

Fenestrated capillaries are penetrated by relatively large diaphragm-covered pores. These cells also possess pinocytic vesicles and are enveloped by a continuous basal lamina. Fenestrated capillaries are located in endocrine glands, pancreas, and lamina propria of the intestines, and they also constitute the glomeruli of the kidneys, although their fenestrae are not covered by a diaphragm.

Sinusoidal capillaries are much larger than their fenestrated or continuous counterparts. They are enveloped by a discontinuous basal lamina, and their endothelial cells do not possess pinocytic vesicles. The intercellular junctions of their endothelial cells display gaps, thus permitting leakage of material into and

out of these vessels. Sinusoidal capillaries are located in the liver, spleen, lymph nodes, bone marrow, and suprarenal cortex.

2. Capillary Permeability

Capillary permeability is dependent not only on the endothelial cells constituting the capillary but also on the [physico]chemical characteristics, such as size, charge, and shape, of the traversing substance. Some molecules, such as H_2O, diffuse through the junctions between endothelial cells, whereas others are actively transported by carrier proteins and pinocytotic vesicles (a process known as **transcytosis**) across the endothelial cell plasma membrane.

Still others move through fenestrae or through gaps in the intercellular junctions. Certain pharmacological agents, such as **bradykinin** and **histamine**, have the ability to alter capillary permeability. **Leukocytes** leave the bloodstream by passing through intercellular junctions of the endothelial cells (**diapedesis**) to enter the extracellular spaces of tissues and organs.

D. Veins

Veins, unlike arteries, are low-pressure vessels that conduct blood from the tissues of the body back to the heart (Table 8-3). Generally, they have larger lumina and thinner walls with fewer layers of smooth muscle cells than do their companion arteries. Also, many veins contain valves in the lumen that prevent retrograde blood flow. Because the lumina of veins are much larger than those of their companion arteries, veins contain at least twice the amount of blood than do the arteries.

Table 8-3 Characteristics of Veins

Type of Vein	Tunica Intima	Tunica Media	Tunica Adventitia
Large veins	Endothelium, basal lamina, subendothelial CT, some veins possess valves	Connective tissue (CT) and a few layers of smooth muscle cells	Bundles of smooth muscle cells are oriented longitudinally. Cardiac muscle cells located where veins enter into the heart; layers of collagen fiber bundles with fibroblasts
Medium and small veins	Endothelium, basal lamina, subendothelial CT, some veins possess valves	Reticular and elastic fibers and some smooth muscle cells	Layers of collagen fiber bundles containing fibroblasts
Venules	Endothelium, basal lamina, (pericytes are associated with some postcapillary venules)	Some connective tissue, along with a few smooth muscle cells	Some collagen fiber bundles and a few fibroblasts

II. LYMPHATIC VASCULAR SYSTEM

Lymphatic capillaries begin as blind-ending vessels. Excess extracellular fluid enters these capillaries and becomes known as lymph; this fluid is delivered into lymphatic vessels of larger and larger diameters. Interspersed among these vessels are a series of lymph nodes that filter the lymph. The lymphatic vessels eventually deliver their contents into the **thoracic** and **right lymphatic ducts** that empty the lymph into large veins in the root of the neck. Large lymphatic vessels are similar in structure to small veins except that they possess valves, have larger lumina, and have thinner walls.

CLINICAL CONSIDERATIONS

Valve Defects

Children who have had rheumatic fever may develop valve defects. These valve defects may be related to improper closing (**incompetency**) or improper opening (**stenosis**). Fortunately, most of these defects can be repaired surgically.

Aneurysm

A damaged vessel wall may, over time, become weakened and begin to enlarge and form a bulging defect known as an aneurysm. This condition occurs most often in large vessels such as the aorta and renal artery. If undetected or left untreated, it may rupture without warning and cause internal bleeding with fatal consequences. Surgical repair is possible, depending on the health of the individual.

Atherosclerosis

Atherosclerosis, the deposition of plaque within the walls of large- and medium-sized arteries, results in reduced blood flow within that vessel. If this condition involves the coronary arteries, the decreased blood flow to the myocardium causes coronary heart disease. The consequences of this disease may be angina pectoris, myocardial infarct, chronic ischemic cardiopathy, or sudden death.

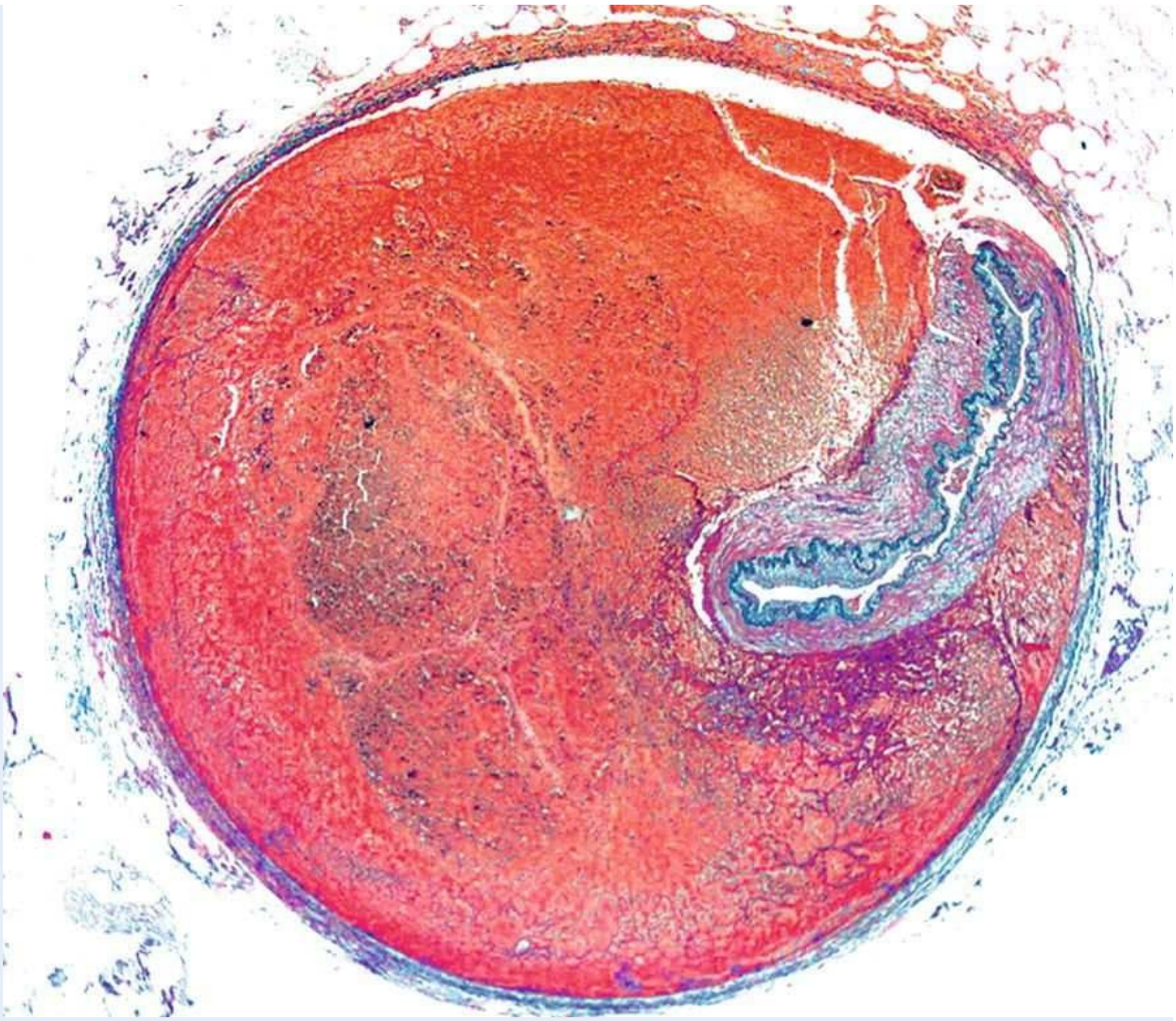

This is a photomicrograph of an aneurysm of the renal artery. The blood escaping from the lumen dissected the vessel wall and pooled between the tunica media and the tunica adventitia. (Reprinted from Mills SE, et al., eds. Sternberg's Diagnostic Surgical Pathology, 6th ed. Philadelphia: Lippincott Williams & Wilkins, 2015. p. 1356, with permission).

Raynaud's Disease

Raynaud's disease is an idiopathic condition in which the arterioles of the fingers and toes go into sudden spasms lasting minutes to hours, cutting off blood supply to the digits with a resultant cyanosis and loss of sensation. This condition, affecting mostly younger women, is believed to be due to exposure to cold as well as to the patient's emotional state. Other causes include atherosclerosis, scleroderma, injury, and reaction to certain medications.

von Willebrand's Disease

von Willebrand's disease is a genetic disorder in which either the individual is incapable of producing a normal quantity of von Willebrand factor or the factor that he or she produces is deficient. Most individuals have a mild form of the condition that is not life threatening. These individuals have problems with the process of blood clotting and display symptoms such as bruising easily, longer bleeding time, excessive bleeding from tooth extraction, excessive menstrual bleeding, and bloody mucous membranes.

Stroke

Stroke is a condition in which blood flow to a part of the brain is interrupted either due to a blockage of blood vessels or because of hemorrhage of blood vessels. The lack of blood causes anoxia of the affected region with a consequent death of the neurons of that region, resulting in weakness, paralysis, sensory loss, or the inability to speak. If stroke victims can reach a health facility equipped with dealing with the problem, then, depending on the extent of the injury, they can be rehabilitated to recover some or all of the lost function.

Acute Rheumatic Fever

Rheumatic fever, a frequent sequale of **group A b-hemolytic streptococcal pharyngitis**, is an inflammatory response to the bacterial insult. Although many body organs may be affected, most patients recover, although in some cases the heart bears permanent injury. In first-world countries, where the streptococcal infection is aggressively treated by antibiotics, the occurrence of rheumatic fever is much less than in underdeveloped nations. In affected children, usually between 5 and 15 years of age, the symptoms appear a few weeks after an untreated strep throat infection has been resolved, and these patients may exhibit painful, swollen joints, skin rash, chest pain, fever, and small nodules deep to the skin. The symptoms disappear in less than a month; however, a number of years later a small percentage of these children develop damaged **mitral valves** (left atrioventricular valve).

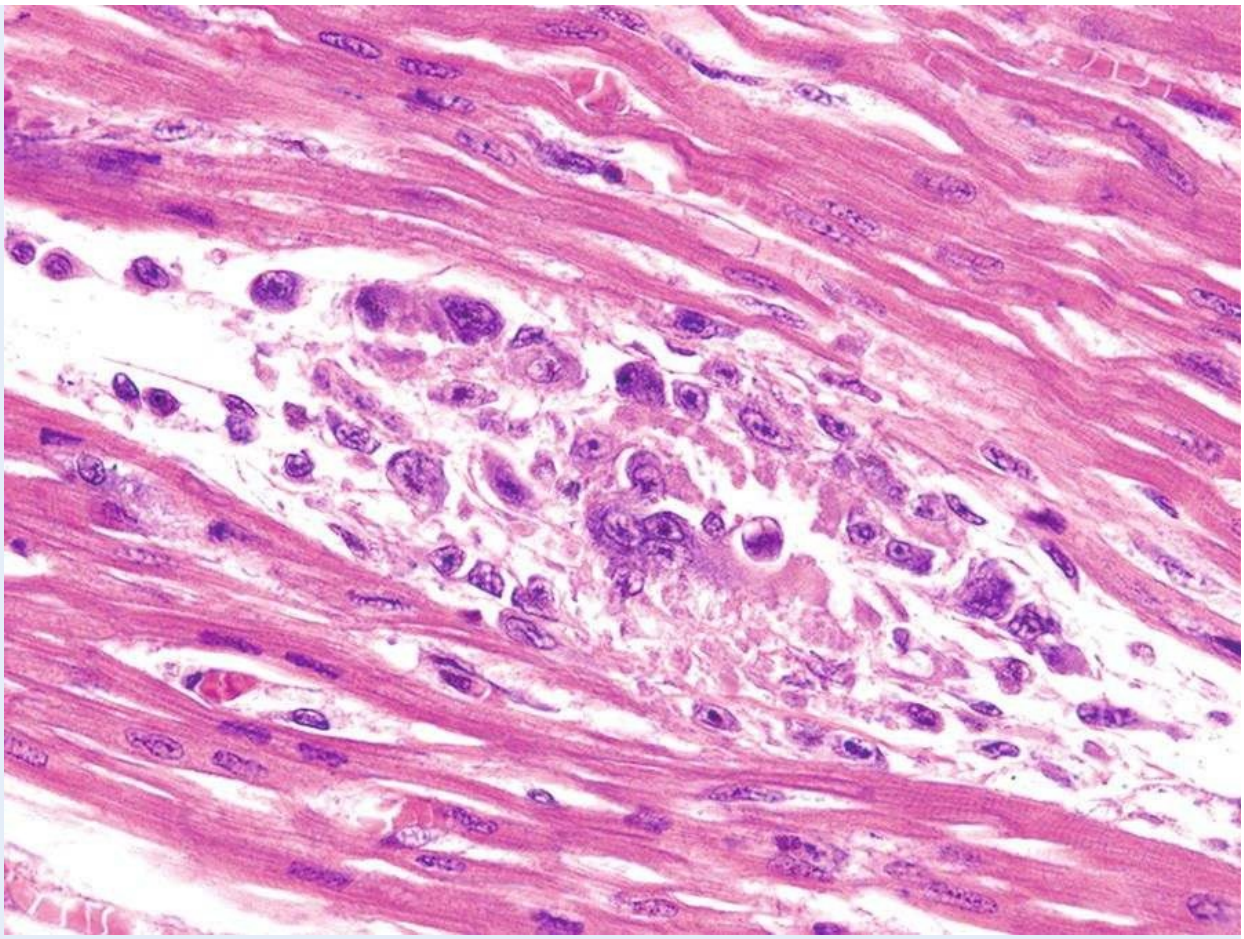

The myocardium of a patient who died from acute rheumatic fever displays the presence of Aschoff bodies, composed of plasma cells, lymphocytes, macrophages, and multibucleated giant Aschoff cells. (Reprinted from Mills SE, et al., eds. Sternberg's Diagnostic Surgical Pathology, 6th ed. Philadelphia: Lippincott Williams & Wilkins, 2015. p. 1319, with permission).

GRAPHIC 8-1 Artery and Vein

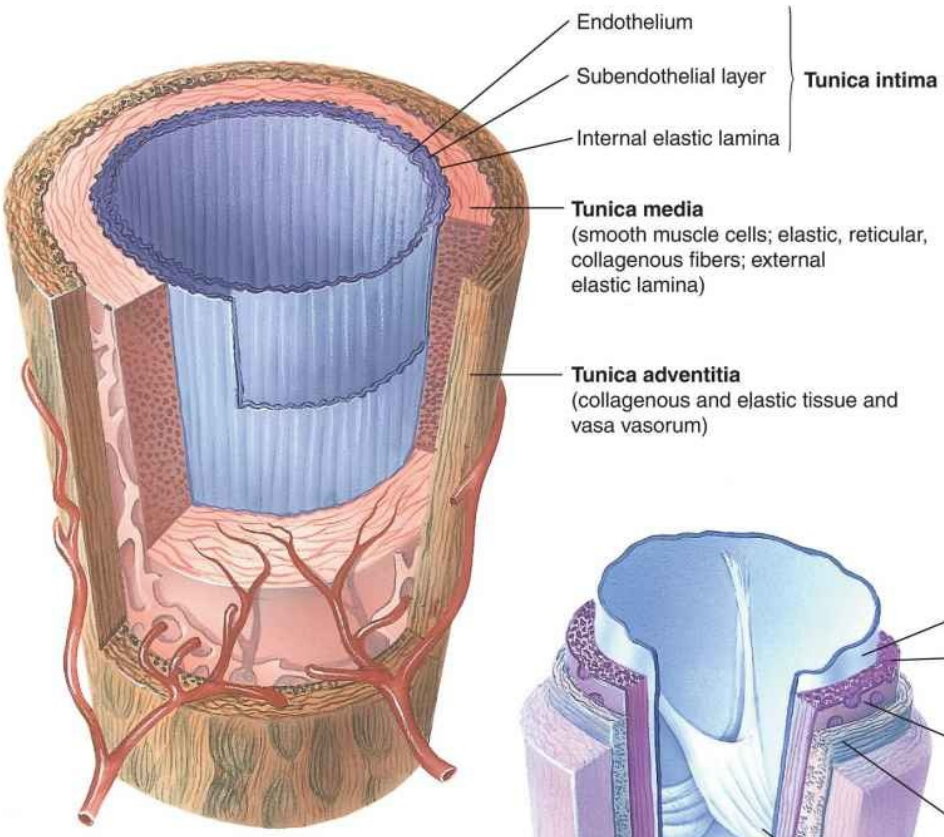

Muscular Artery

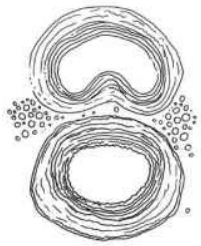

Veins, unlike arteries, may possess **valves** that prevent the reflux of blood

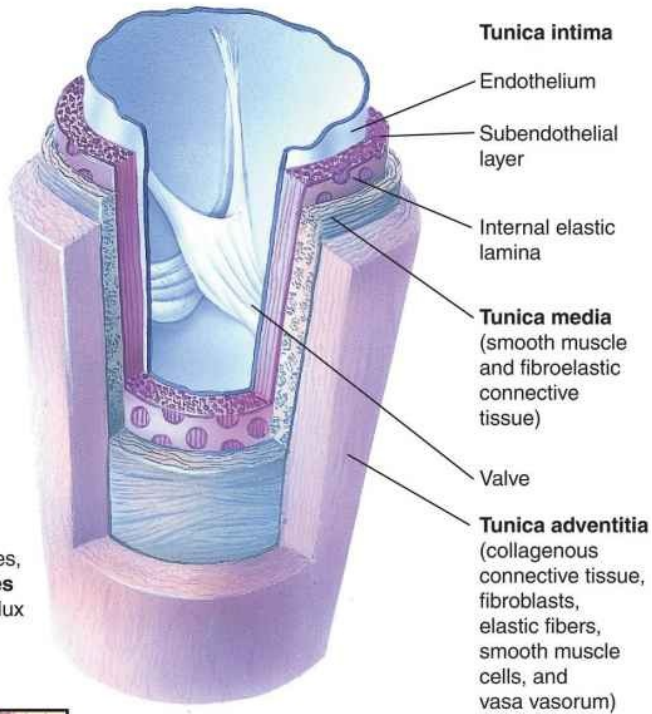

Large Vein

H & E stain

Orcein stain

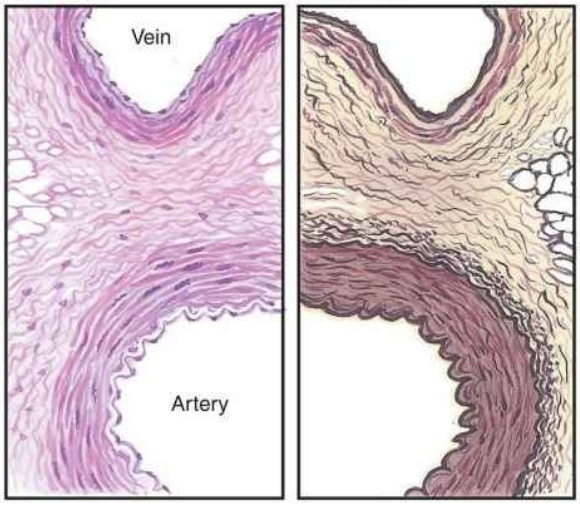

Arteries have a more muscular wall, thus a much thicker tunica media than the veins, and they have a greater amount of elastic tissue. Conversely, the tunica adventitia of veins are much thicker than those of the arteries.

The outermost layer is the **tunica adventitia**, composed of fibroelastic connective tissue, whose vessels, the **vasa vasorum**, penetrate the outer regions of the tunica media, supplying its cells with nutrients.

GRAPHIC 8-2 Capillary Types

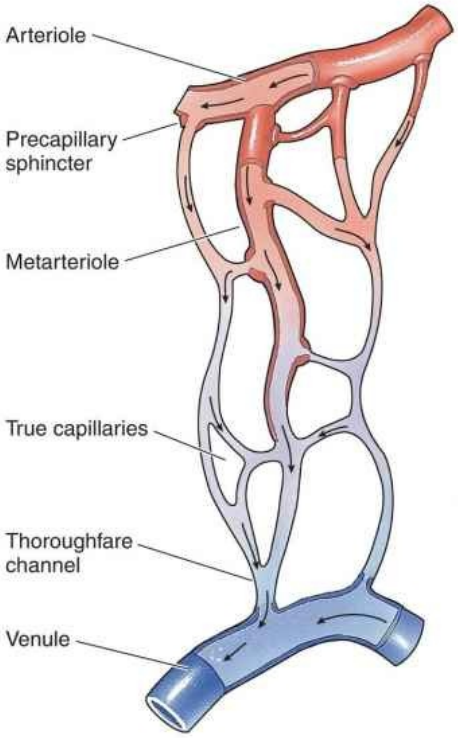

Some capillary beds, such as those of the skin, are designed so that they may be bypassed under certain circumstances. One method whereby blood flow may be controlled is the use of **central channels** that convey blood from and arteriole to a venule. The proximal half of the central channel is a **metarteriole**, a vessel with an incomplete smooth muscle coat. Flow of blood into each capillary that arises from the metarteriole is controlled by a smooth muscle cell, the **precapillary sphincter**. The distal half of the central channel is the **thoroughfare channel**, which possesses no smooth muscle cells and accepts blood from the capillary bed. If the capillary bed is to be bypassed, the precapillary sphincters contract, preventing blood flow into the capillary bed, and the blood goes directly into the venule.

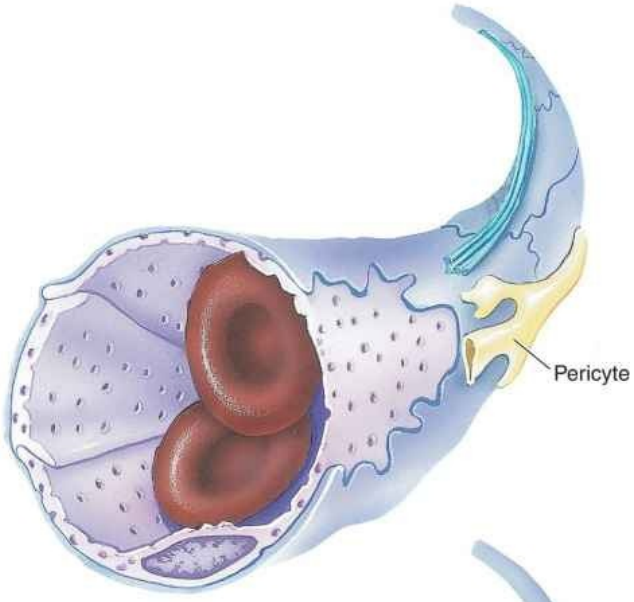

Continuous Capillary

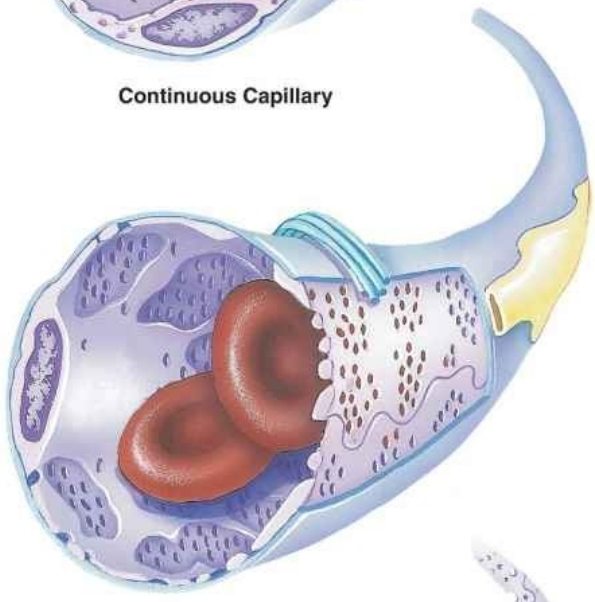

Fenestrated Capillary

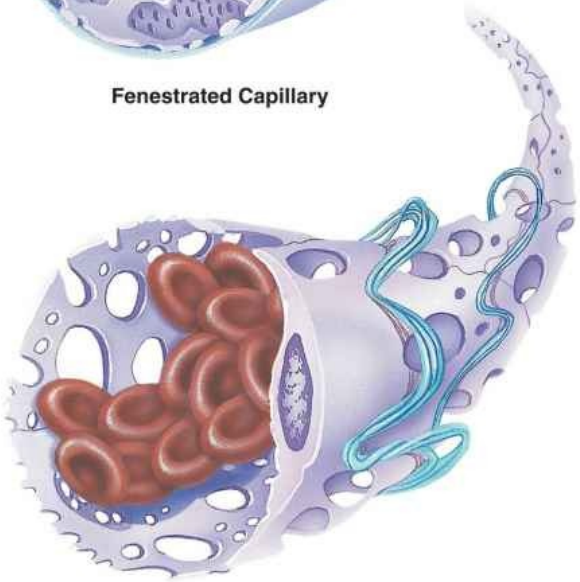

Sinusoidal (Discontinuous) Capillary

Capillaries consists of a simple squamousv epithelium rolled into a narrow cylinder 8–10 μm in diameter. **Continuous (somatic) capillaries** have no fenestrae: material transverses the endothelial cell in either direction via **pinocytotic vesicles. Fenestrated (visceral) capillaries** are characterized by the presence of perforations, **fenestrae**, 60–80 μm in diameter, which may or may not be bridged by a diaphraga. **Sinusoidal capillaries** have a large lumen (30–40 μm in diameter), possess numerous fenestrae, have discontinuous basal lamina, and lack pinocytotic vesicles. Frequently, adjacent endothelial cells of sinusoidal capillaries overlap one another in an incomplete fashion

PLATE 8-1 Elastic Artery

FIGURE 1 Elastic artery. l.s. Aorta. Monkey. Plastic section. ×132.

This low-magnification photomicrograph displays almost the entire thickness of the wall of the aorta, the largest artery of the body. The **tunica intima** (TI) is lined by a simple squamous epithelium whose nuclei (*Arrowheads*) bulge into the lumen of the vessel. The lines, which appear pale at this magnification, are elastic fibers and laminae, whereas the nuclei belong to smooth muscle cells and connective tissue cells. The internal elastic lamina is not readily identifiable because the intima is rich in elastic fibers. The **tunica media** (TM) is composed of smooth muscle cells whose **nuclei** (N) are clearly evident. These smooth muscle cells lie in the spaces between the concentrically layered **fenestrated membranes** (FM), composed of elastic tissue. The **external elastic lamina** (xEL) is that portion of the media that adjoins the adventitia. The outermost coat of the aorta, the **tunica adventitia** (TA), is composed of collagenous and elastic fibers interspersed with connective tissue cells and blood vessels, the **vasa vasorum** (VV). Regions similar to the *boxed areas* are presented in Figures 2 and 3.

FIGURE 2 Elastic artery. x.s. Monkey. Plastic section. ×540.

This is a higher magnification of a region of the tunica intima, similar to the *boxed area* of Figure 1. The endothelial lining of the blood vessel presents **nuclei** (*arrowhead*), which bulge into the **lumen** (L). The numerous **elastic fibers** (EF) form an incomplete elastic lamina. Note that the interstices of the tunica intima house many **smooth muscle cells** (SM), whose nuclei are corkscrew-shaped (*arrows*), indicative of muscle contraction. Although most of the cellular elements are smooth muscle cells, it has been suggested that fibroblasts and macrophages may also be present; however, it is believed that the elastic fibers and the amorphous intercellular substances are synthesized by the smooth muscle cells.

FIGURE 3 Elastic artery. x.s. Monkey. Plastic section. ×540.

This is a higher magnification of the tunica adventitia similar to the *boxed region* of Figure 1. The outermost region of the **tunica media** (TM) is demarcated by the **external elastic lamina** (xEL). The **tunica adventitia** (TA) is composed of thick bundles of **collagen fibers** (CF) interspersed with elastic fibers. Observe the nuclei of **fibroblasts** (F) located in the interstitial spaces among the collagen fiber bundles. Since the vessel wall is very thick, nutrients diffusing from the lumen cannot serve the entire vessel; therefore, the adventitia is supplied by small vessels known as **vasa vasorum** (VV). Vasa vasorum provide circulation not only for the tunica adventitia but also for the outer portion of the tunica media. Moreover, lymphatic vessels (not observed here) are also present in the adventitia.

FIGURE 4 Elastic artery. x.s. Human. Elastic stain. Paraffin section. ×132.

The use of a special stain to demonstrate the presence of concentric elastic sheets, known as **fenestrated membranes** (FM), displays the highly elastic quality of the aorta. The number of fenestrated membranes, as well as the thickness of each membrane, increase with age, so that the adult will possess almost twice as many of these structures as an infant. These membranes are called fenestrated, since they possess spaces (*arrows*) through which nutrients and waste materials diffuse. The interstices between the fenestrated membranes are occupied by smooth muscle cells, whose **nuclei** (N) are evident, as well as amorphous intercellular materials, collagen, and fine elastic fibers. The **tunica adventitia** (TA) is composed mostly of **collagenous fiber bundles** (CF) and some **elastic fibers** (EF). Numerous **fibroblasts** (F) and other connective tissue cells occupy the adventitia.

KEY

CF	collagen fiber	**L**	lumen	**TI**	tunica intima
EF	elastic fiber	**N**	nucleus	**TM**	tunica media
F	fibroblast	**SM**	smooth muscle cell	**VV**	vasa vasorum
FM	fenestrated membrane	**TA**	tunica adventitia	**xEL**	external elastic lamina

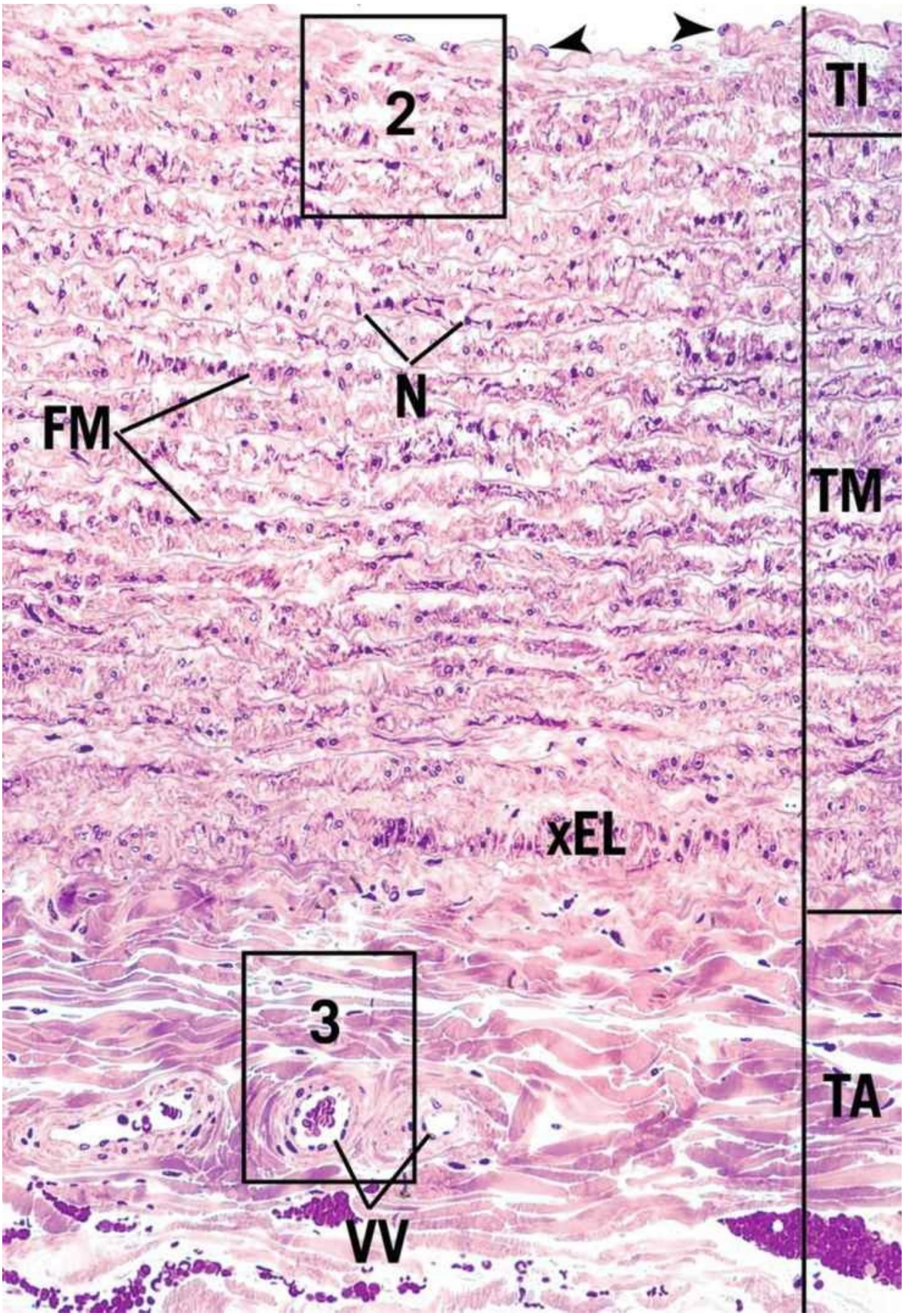
2
TI
N
FM
TM
xEL
3
TA
VV

FIGURE 1

L
EF
SM

FIGURE 2

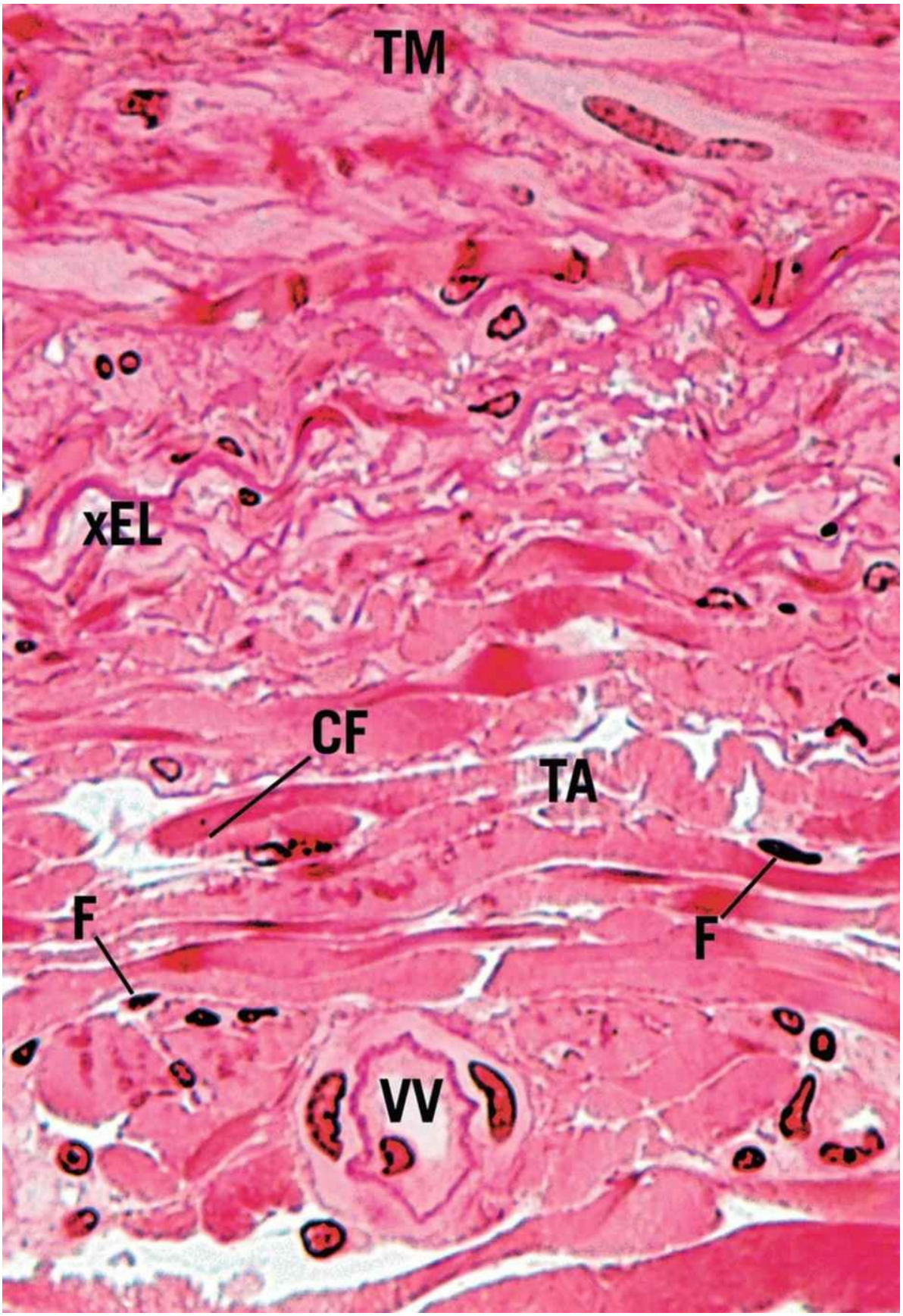
TM
xEL
CF
TA
F
F
VV

FIGURE 3

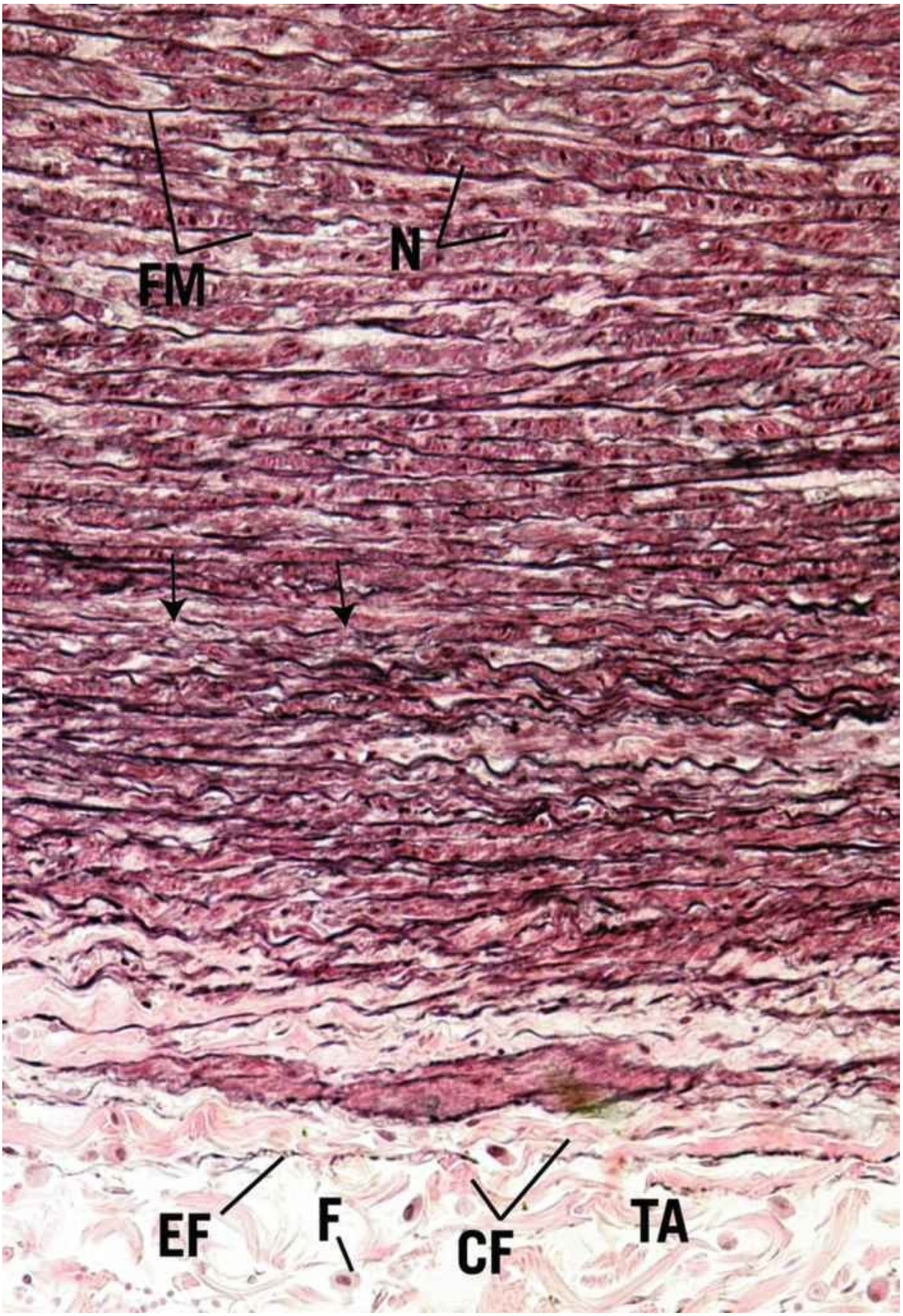
FM
N
EF
F
CF
TA

FIGURE 4

PLATE 8-2 Muscular Artery, Vein

FIGURE 1 Artery and vein. x.s. Monkey. Plastic section. ×132.

This low-magnification photomicrograph presents a **muscular artery** (MA) and corresponding **vein** (V). Observe that the wall of the artery is much thicker than that of the vein and contains considerably more muscle fibers. The three concentric tunicae of the artery are evident. The **tunica intima** (TI), with its **endothelial layer** (En) and **internal elastic lamina** (iEL), is readily apparent. The thick **tunica media** (TM) is identified by the circularly or spirally displayed **smooth muscle cells** (SM) that are embedded in an elastic type of intercellular material. These elastic fibers, as well as the external elastic lamina—the outermost layer of the tunica media—are not apparent with hematoxylin and eosin stain. The **tunica adventitia** (TA), almost as thick as the media, contains no smooth muscle cells. It is composed chiefly of **collagen** (CF) and **elastic** (EF) fibers as well as fibroblasts and other connective tissue cells. The wall of the companion vein presents the same three tunicae: **intima** (TI), **media** (TM), and **adventitia** (TA); however, all three (but especially the media) are reduced in thickness.

FIGURE 2 Artery and vein. x.s. Elastic stain. Paraffin section. ×132.

The elastic stain used in this transverse section of a **muscular artery** (MA) and corresponding **vein** (V) clearly demonstrates the differences between arteries and veins. The **tunica intima** (TI) of the artery stains dark, due to the thick internal elastic lamina, whereas that of the vein does not stain nearly as intensely. The thick **tunica media** (TM) of the artery is composed of numerous layers of circularly or spirally disposed **smooth muscle cells** (SM) with many elastic fibers ramifying through this tunic. The **tunica media** (TM) of the vein has only a few smooth muscle cell layers with little intervening elastic fibers. The **external elastic lamina** (xEL) of the artery is much better developed than that of the vein. Finally, the **tunica adventitia** (TA) constitutes the bulk of the wall of

the vein and is composed of **collagenous** (CF) and **elastic** (EF) fibers. The **tunica adventitia** (TA) of the artery is also thick, but it constitutes only about half the thickness of its wall. It is also composed of collagenous and elastic fibers. Both vessels possess their own **vasa vasorum** (VV) in their tunicae adventitia. A region similar to the *boxed area* is presented at a higher magnification in Figure 3.

FIGURE 3 Artery. x.s. Elastic stain. Paraffin section. ×132.

This photomicrograph is a higher magnification of a region similar to the *boxed area* of Figure 2. The **endothelium** (En), subendothelial connective tissue (*arrow*), and the highly contracted **internal elastic lamina** (iEL) are readily evident. These three structures constitute the tunica intima of the muscular artery. The **tunica media** (TM) is very thick and consists of many layers of spirally or circularly disposed **smooth muscle cells** (SM), whose **nuclei** (N) are readily identifiable with this stain. Numerous **elastic fibers** (EF) ramify through the intercellular spaces between smooth muscle cells. The **external elastic lamina** (xEL), which constitutes the outermost layer of the tunica media, is seen to advantage in this preparation. Finally, note the **collagenous** (CF) and **elastic** (EF) fibers of the **tunica adventitia** (TA), as well as the nuclei (*arrowhead*) of the various connective tissue cells.

FIGURE 4 Large vein. Vena cava. x.s. Human. Paraffin section. ×270.

Large veins, as the inferior vena cava in this photomicrograph, are very different from the medium-sized veins of Figures 1 and 2. The **tunica intima** (TI) is composed of **endothelium** (EN) and some subendothelial connective tissue, whereas the **tunica media** (TM) is greatly reduced in thickness and contains only occasional smooth muscle cells. The bulk of the wall of the vena cava is composed of the greatly thickened **tunica adventitia** (TA), consisting of three concentric regions. The innermost layer (1) displays thick collagen bundles (*arrows*) arrayed in a spiral configuration, which permits it to become elongated or shortened, with respiratory excursion of the diaphragm. The middle layer (2) presents smooth muscle (or cardiac muscle) cells, longitudinally disposed. The outer layer (3) is characterized by thick bundles of **collagen fibers** (CF)

interspersed with elastic fibers. This region contains **vasa vasorum** (VV), which supply nourishment to the wall of the vena cava.

KEY

CF	collagen fiber	**N**	nucleus	**V**	vein
EF	elastic fiber	**SM**	smooth muscle cell	**VV**	vasa vasorum
En	endothelial layer	**TA**	tunica adventitia	**xEL**	external elastic lamina
iEL	internal elastic lamina	**TI**	tunica intima		
MA	muscular artery	**M**	tunica media		

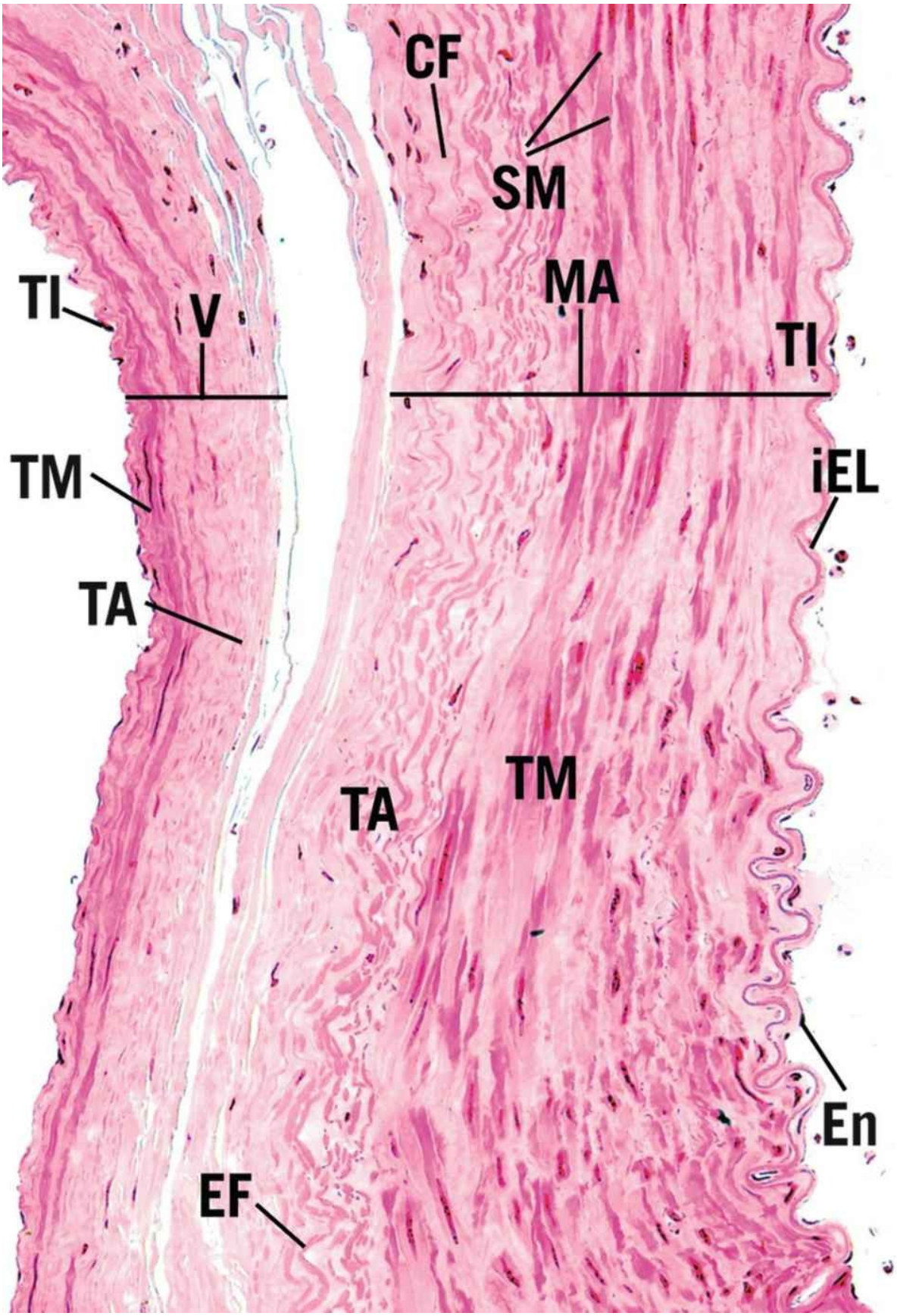
CF
SM
MA
TI
V
TI
TM
iEL
TA
TA
TM
En
EF

FIGURE 1

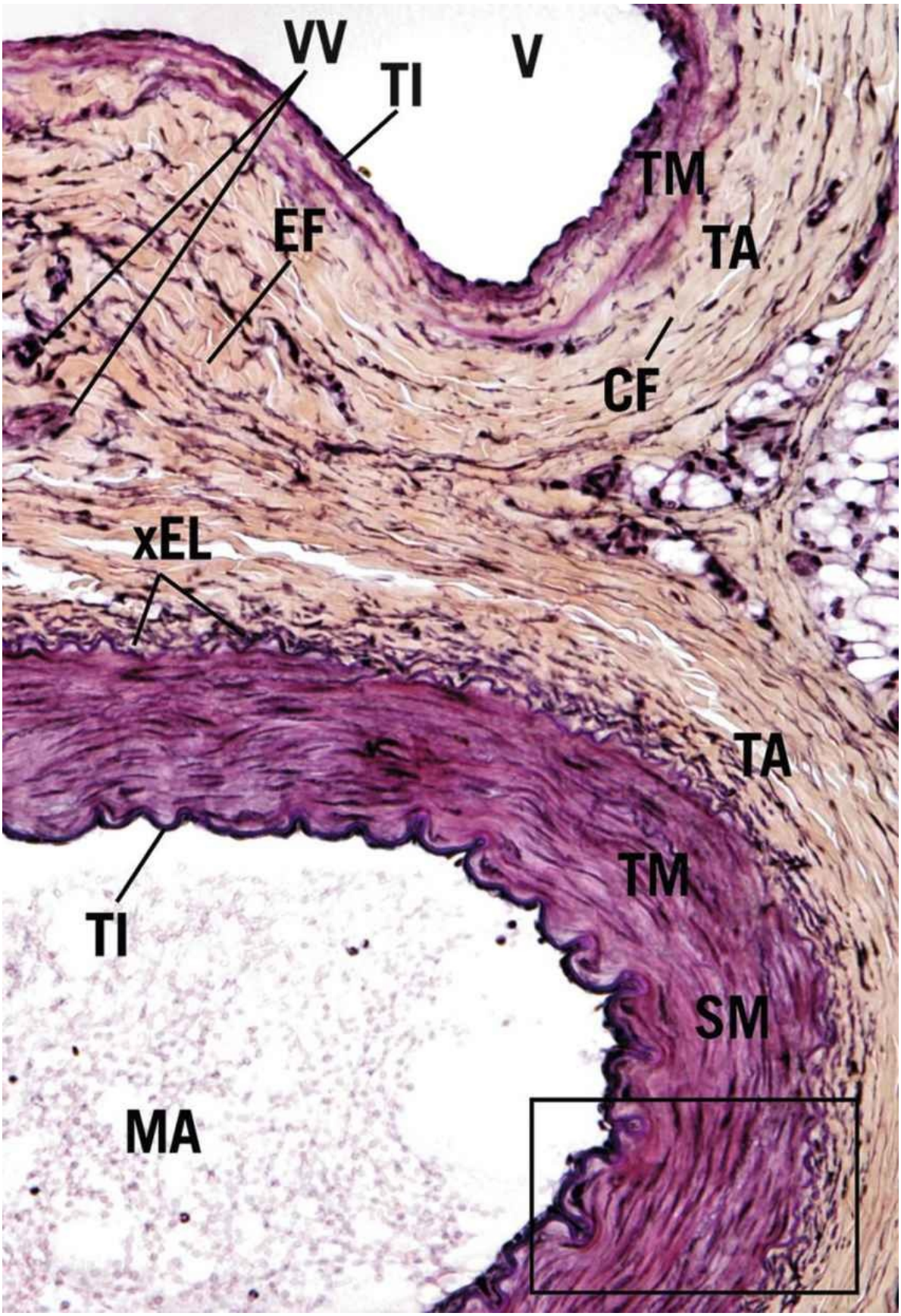
VV
TI
V
TM
EF
TA
CF
xEL
TA
TM
TI
SM
MA

FIGURE 2

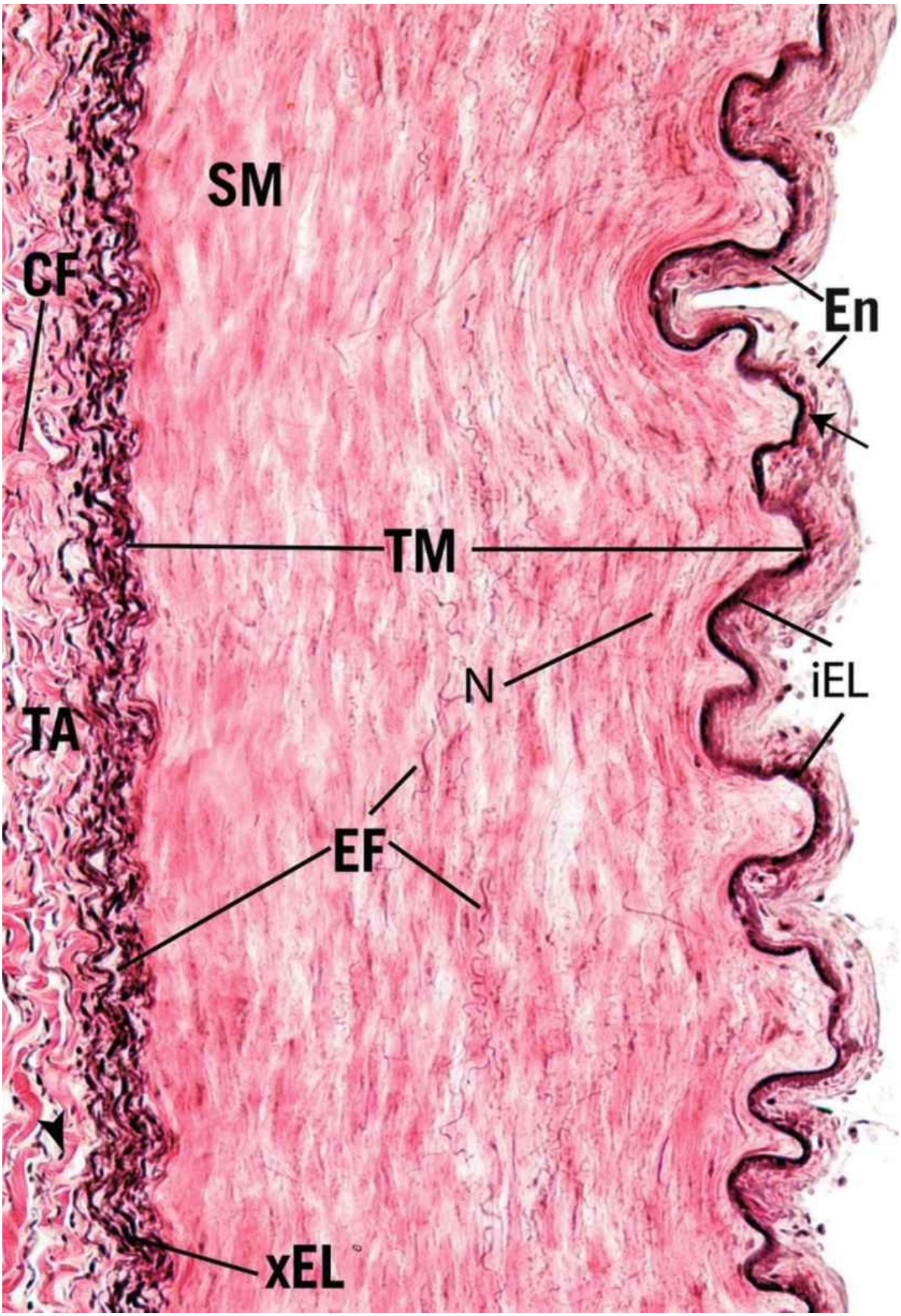
SM
CF
En
TM
N
iEL
TA
EF
xEL

FIGURE 3

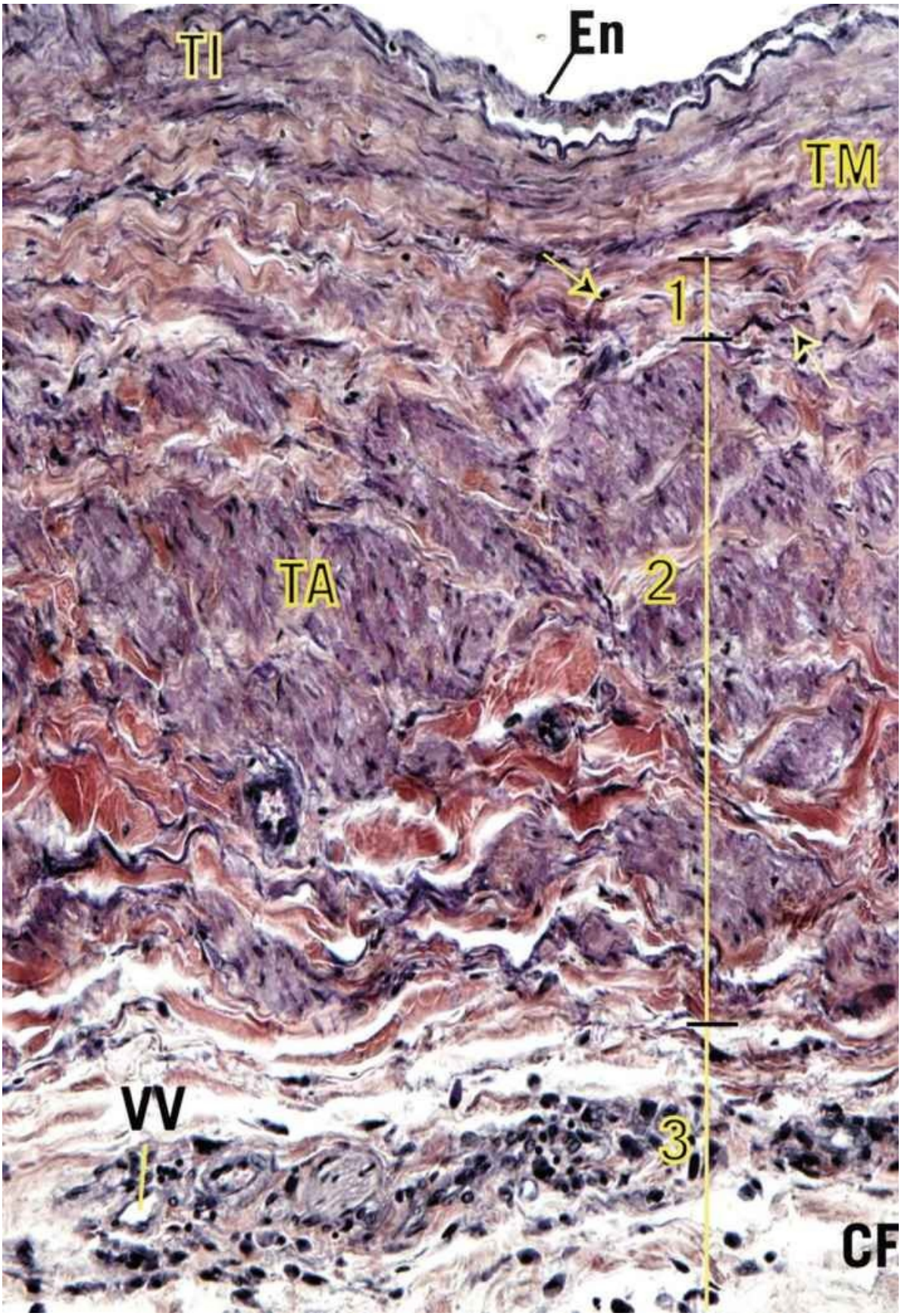
TI
En
TM
1
TA
2
VV
3
CF

FIGURE 4

PLATE 8-3 Arterioles, Venules, Capillaries, Lymph Vessels

FIGURE 1 Arteriole and venule. l.s. Monkey. Plastic section. ×270.

This longitudinal section of a large **arteriole** (A) and companion **venule** (Ve) from the connective tissue septum of a monkey submandibular gland displays a **duct** (D) of the gland between the two vessels. Observe that the thickness of the arteriole wall approximates the diameter of the **lumen** (L). The endothelial cell **nuclei** (N) are readily evident in both vessels, as are the **smooth muscle cells** (SM) of the tunica media. The arteriole also presents an **internal elastic lamina** (iEL) between the tunica media and the endothelial cells. The **tunica adventitia** (TA) of the arteriole displays nuclei of fibroblasts, whereas those of the venule merge imperceptibly with the surrounding connective tissue. Glandular acini are evident in this field as are **serous units** (SU) and **serous demilunes** (SD).

FIGURE 2 Arteriole and venule. x.s. Monkey. Plastic section. ×540.

This small **arteriole** (A) and its companion **venule** (Ve) are from the submucosa of the fundic region of a monkey stomach. Observe the obvious difference between the diameters of the **lumina** (L) of the two vessels as well as the thickness of their walls. Due to the greater muscularity of the **tunica media** (TM) of the arteriole, the **nuclei** (N) of its endothelial cells bulge into its round lumen. The **tunica media** (TM) of the venule is much reduced, whereas the **tunica adventitia** (TA) is well developed and is composed of **collagenous connective tissue** (CT) interspersed with elastic fibers (not evident in this hematoxylin and eosin section).

FIGURE 3 Capillary. l.s. Monkey. Plastic section. ×540.

In this photomicrograph of the monkey cerebellum, the molecular layer displays longitudinal sections of a capillary. Note that the endothelial cell **nuclei** (N) are occasionally in the field of view. The **cytoplasm** (Cy) of the highly attenuated endothelial cells is visible as thin, dark lines, bordering the **lumina** (L) of the capillary. Red blood cells (*arrows*) are noted to be distorted as they pass through the narrow lumina of the vessel. *Inset*. **Capillary. x.s. Monkey. Plastic section.** ×540. The connective tissue represented in this photomicrograph displays bundles of **collagen fibers** (CF), nuclei of connective tissue cells (*arrow*), and a cross section of a **capillary** (C), whose endothelial cell **nucleus** (N) is clearly evident.

FIGURE 4 Lymphatic vessel. l.s. Monkey. Plastic section. ×270.

This photomicrograph presents a villus from monkey duodenum. Note the simple columnar **epithelium** (E) interspersed with occasional **goblet cells** (GC). The connective tissue lamina propria displays numerous **plasma cells** (PC), **mast cells** (MC), **lymphocytes** (Ly), and **smooth muscle fibers** (SM). The longitudinal section of the **lumen** (L) lined with **endothelium** (En) is a lacteal, a blindly ending lymphatic channel. Since lymph vessels do not transport red blood cells, the lacteal appears to be empty, but in fact it contains lymph. Subsequent to a fatty meal, lacteals contain chylomicrons. Observe that the wall of the lacteal is very flimsy in relation to the diameter of the vessel.

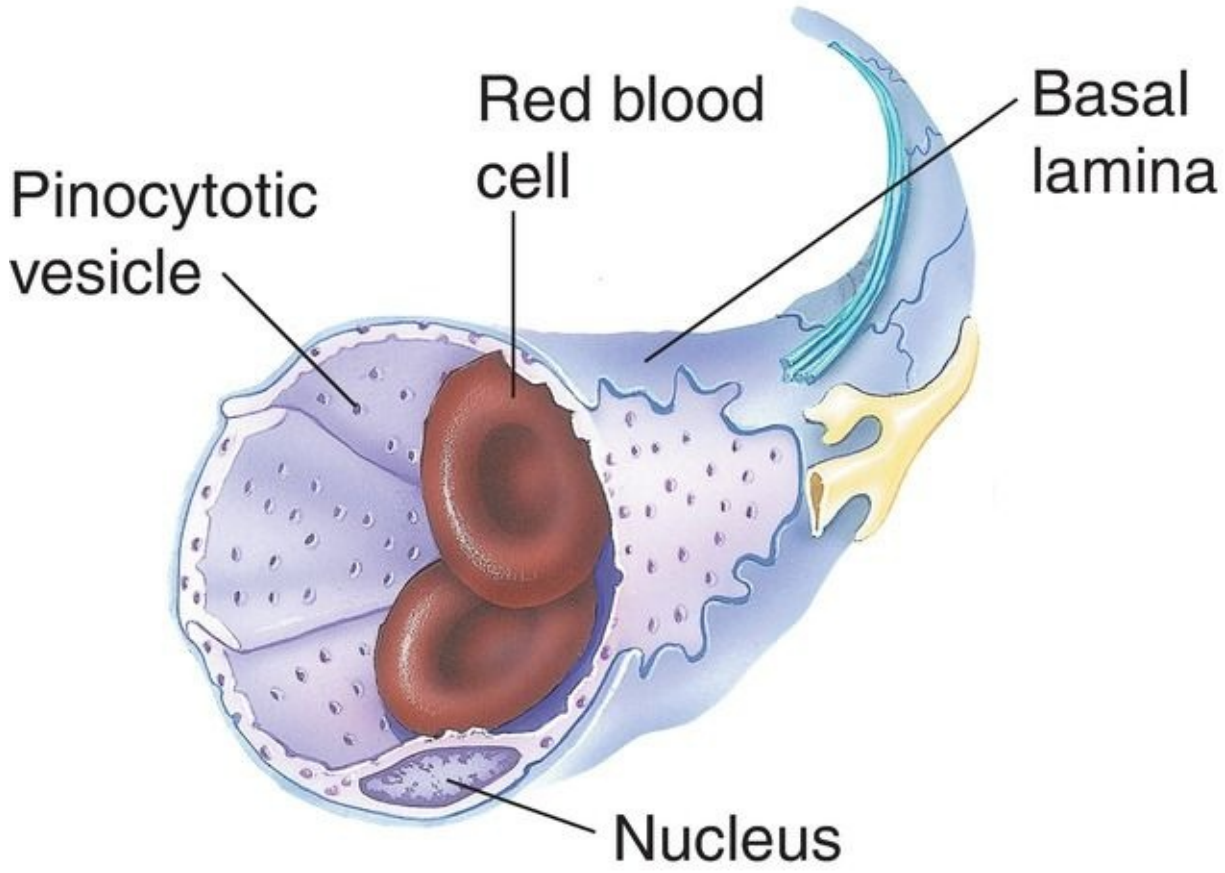

Continuous capillary

KEY

A	arteriole	**En**	endothelium	**SD**	serous demilune
C	capillary	**GC**	goblet cell	**SM**	smooth muscle cell
CF	collagen fiber	**iEL**	internal elastic lamina	**SU**	serous unit
CT	collagenous connective tissue	**L**	lumen	**TA**	tunica adventitia
		Ly	lymphocyte	**TM**	tunica media
Cy	cytoplasm	**MC**	mast cell	**Ve**	venule
D	duct	**N**	nucleus		
E	epithelium	**PC**	plasma cell		

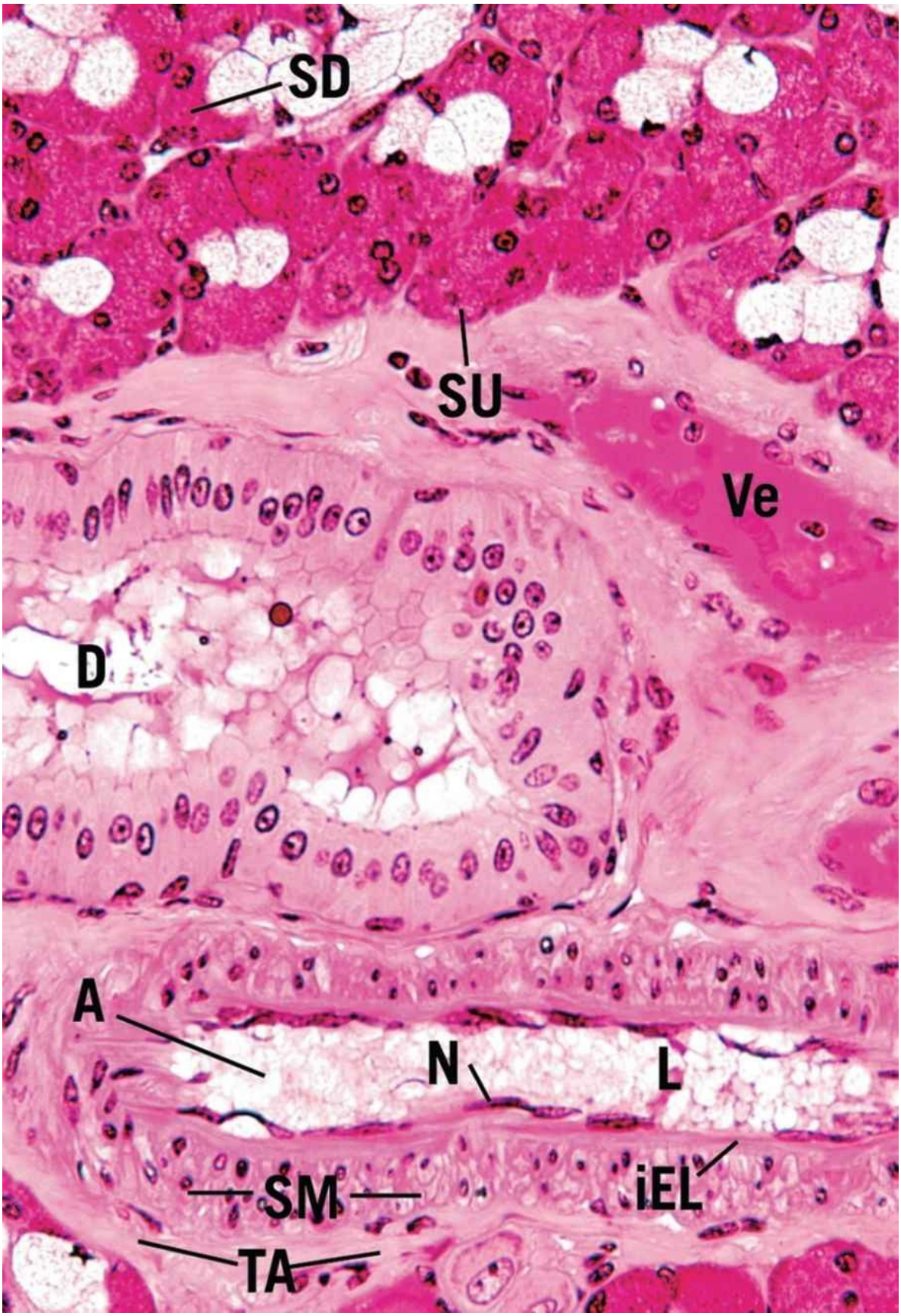
SD
SU
Ve
D
A
N
L
SM
iEL
TA

FIGURE 1

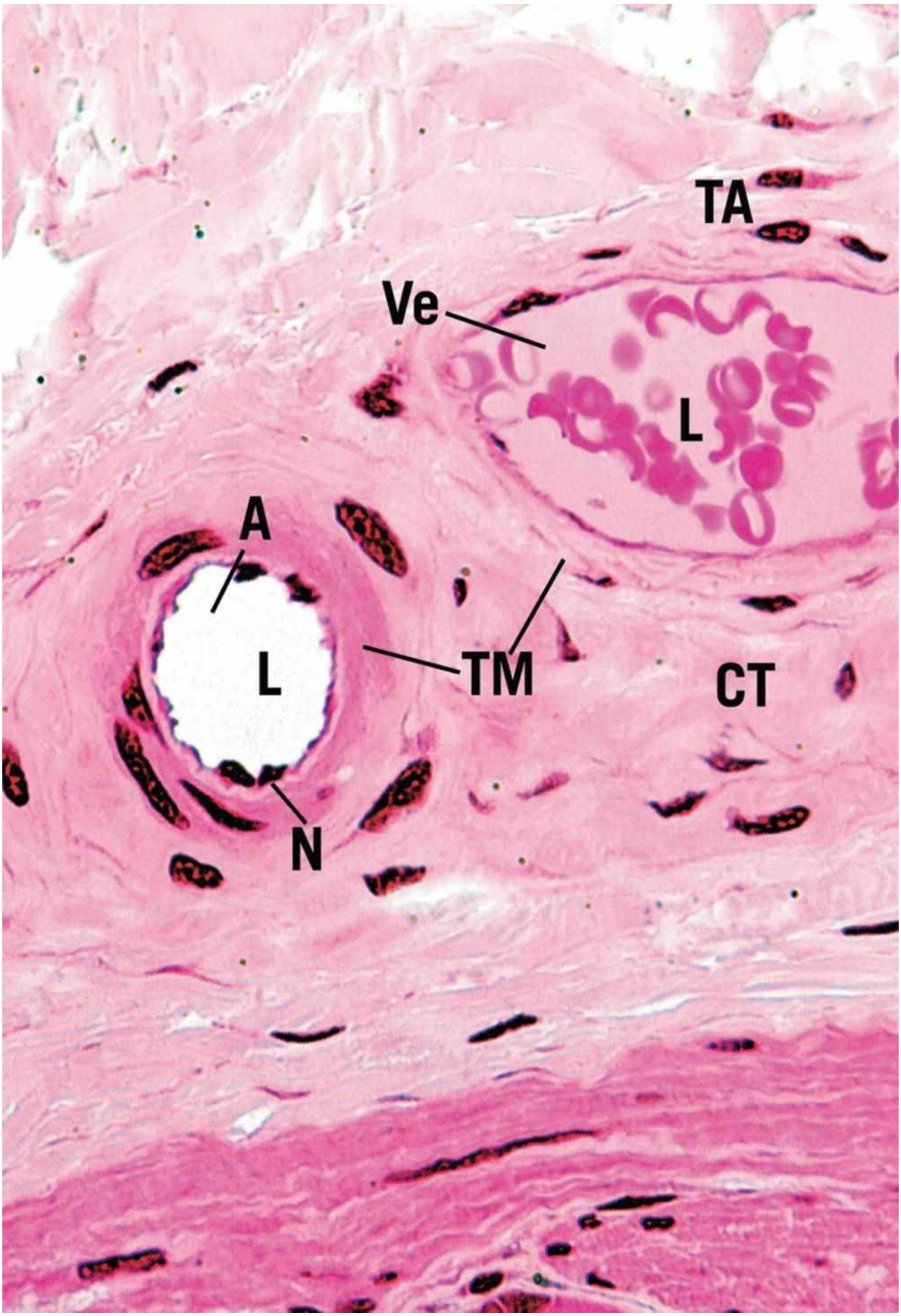
TA
Ve
L
A
L
TM
CT
N

FIGURE 2

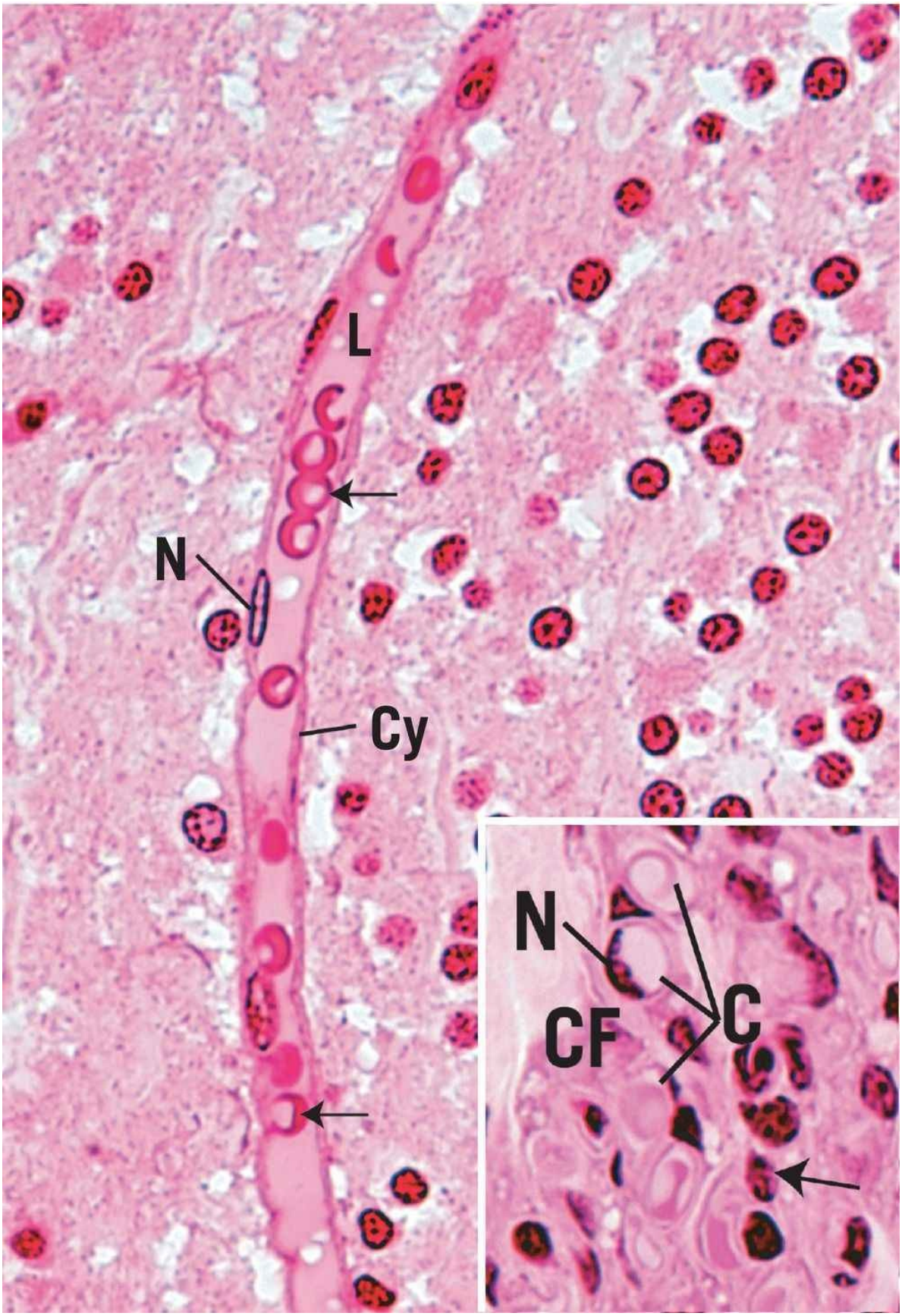
L
N
Cy
N
CF
C

FIGURE 3

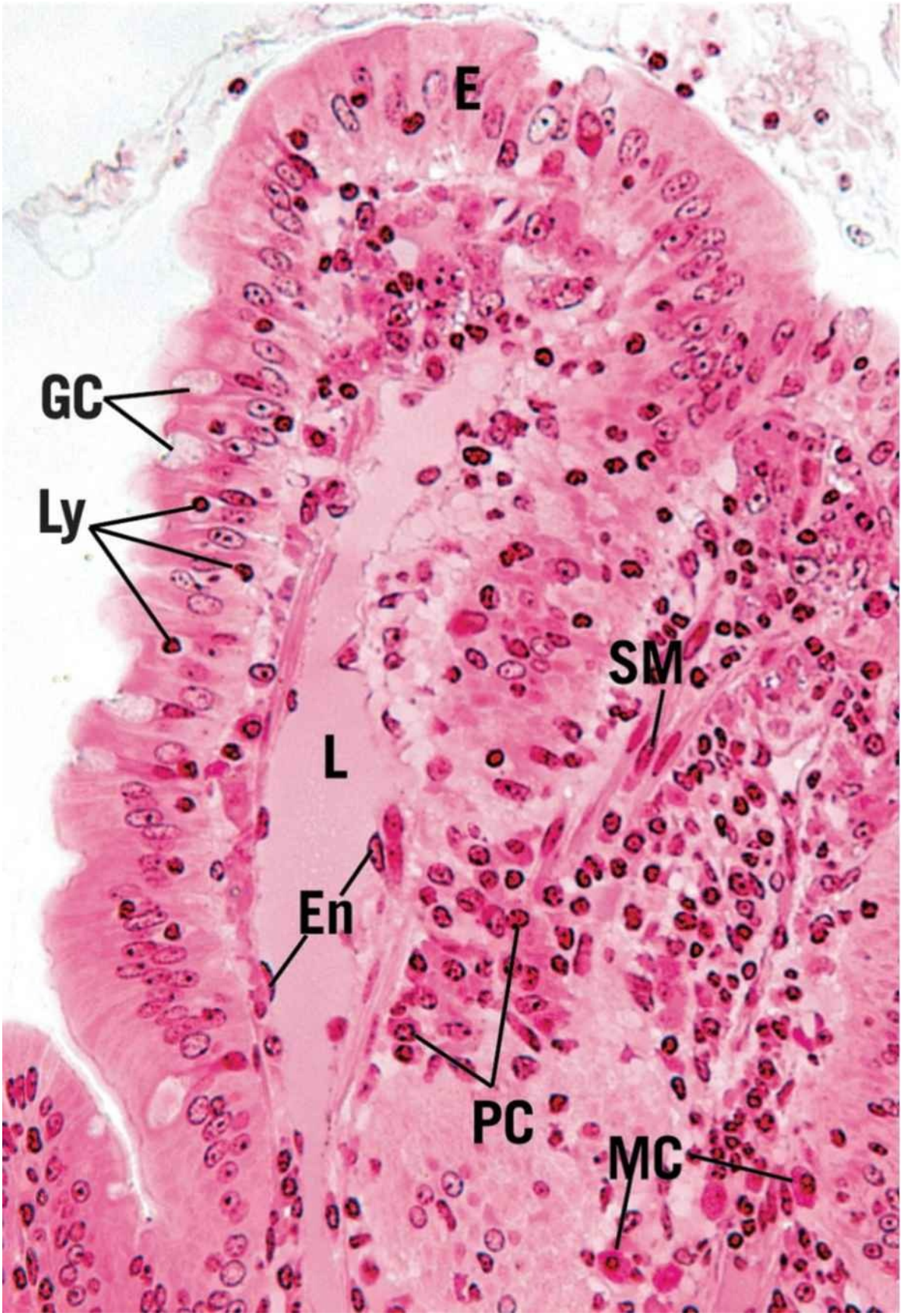
E
GC
Ly
SM
L
En
PC
MC

FIGURE 4

PLATE 8-4 Heart

FIGURE 1 Endocardium. Human. Paraffin section. ×132.

The endocardium, the innermost layer of the heart, is lined by a simple squamous epithelium that is continuous with the endothelial of the various blood vessels entering or exiting the heart. The endocardium is composed of three layers, the innermost of which consists of the **endothelium** (En) and the subendothelial **connective tissue** (CT), whose collagenous fibers and connective tissue cell **nuclei** (N) are readily evident. The middle layer of the endocardium, although composed of dense collagenous and elastic fibers and some smooth muscle cells, is occupied in this photomicrograph by branches of the conducting system of the heart, the **Purkinje fibers** (PF). The third layer of the endocardium borders the thick **myocardium** (My) and is composed of looser connective tissue elements housing blood vessels, occasional adipocytes, and additional connective tissue cells.

FIGURE 2 Purkinje fibers. Iron hematoxylin. Paraffin section. ×132.

The stain utilized in preparing this section of the ventricular myocardium intensively stains **red blood cells** (RBC) and **cardiac muscle cells** (CM). Therefore, the thick bundle of **Purkinje fibers** (PF) is shown to advantage, due to its less dense staining quality. The **connective tissue** (CT) surrounding these fibers is highly vascularized, as evidenced by the red blood cell–filled capillaries. Purkinje fibers are composed of individual cells, each with a centrally placed single **nucleus** (N). These fibers form numerous gap junctions with each other and with cardiac muscle cells. The *boxed area* is presented at a higher magnification in the inset. *Inset*. **Purkinje fibers. Iron hematoxylin. Paraffin section.** ×270. Individual cells of Purkinje fibers are much larger than cardiac muscle cells. However, the presence of peripherally displaced **myofibrils** (m) displaying A and I bands (*arrow*) clearly demonstrates that they are modified cardiac muscle cells. The **nucleus** (N) is surrounded by a clear area, housing

glycogen and mitochondria.

FIGURE 3 Heart valve. l.s. Paraffin section. ×132.

This figure is a montage, displaying a **valve leaflet** (Le) as well as the **endocardium** (EC) of the heart. The leaflet is in the **lumen** (L) of the ventricle, as evidenced by the numerous trapped **red blood cells** (RBC). The **endothelial** (En) lining of the endocardium is continuous with the endothelial lining of the leaflet. The three layers of the endocardium are clearly evident, as are the occasional **smooth muscle cells** (SM) and **blood vessels** (BV). The core of the leaflet is composed of dense collagenous and elastic connective tissue, housing numerous cells whose nuclei are readily observed. Since the core of these leaflets is devoid of blood vessels, the connective tissue cells receive their nutrients directly from the blood in the lumen of the heart via simple diffusion. The connective tissue core of the leaflet is continuous with the skeleton of the heart, which forms a fibrous ring around the opening of the valves.

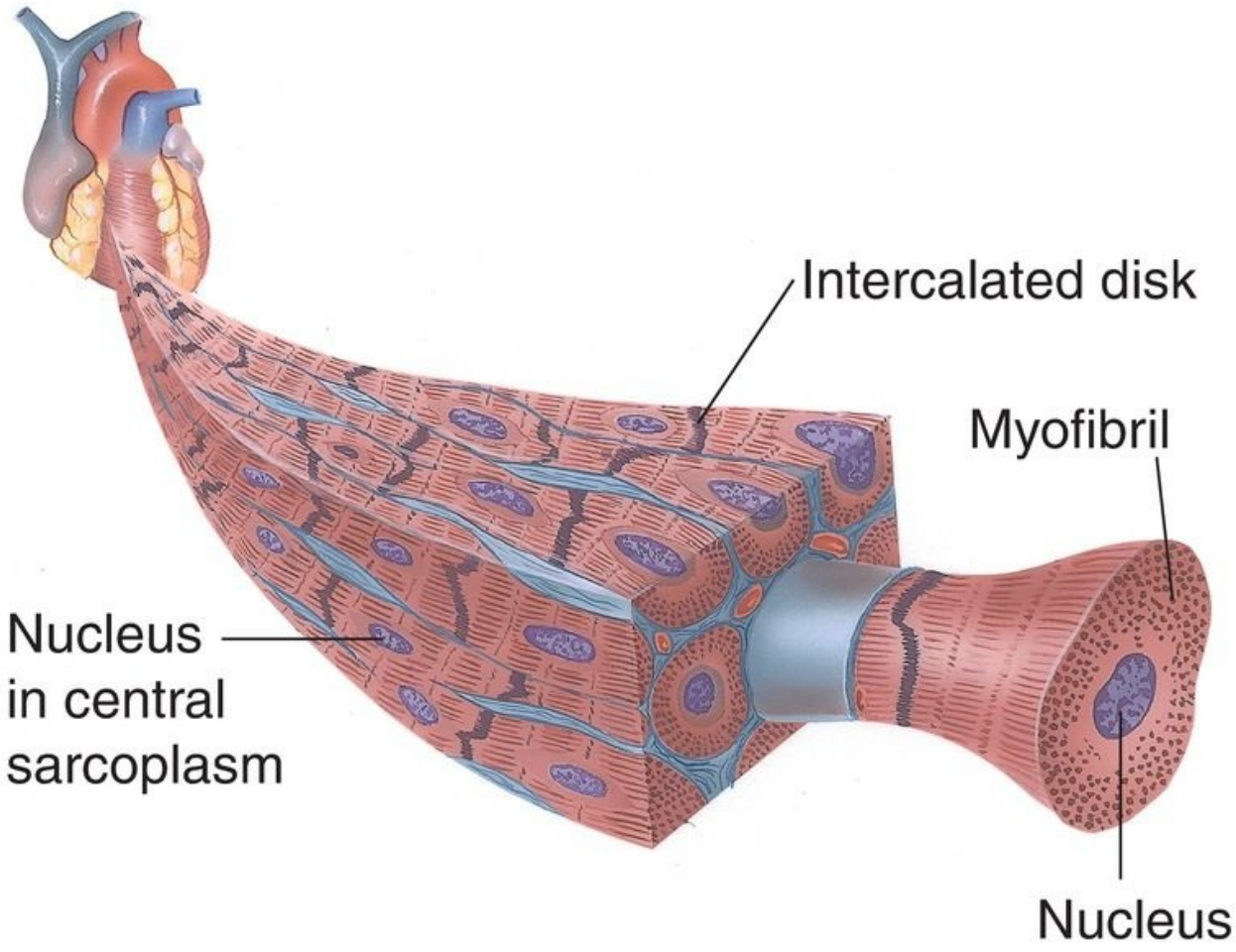

Cardiac muscle

KEY					
BV	blood vessel	**En**	endothelium	**My**	myocardium
CM	cardiac muscle cell	**L**	lumen	**N**	nucleus
CT	connective tissue	**Le**	valve leaflet	**PF**	Purkinje fiber
EC	endocardium	**m**	myofibril	**RBC**	red blood cell

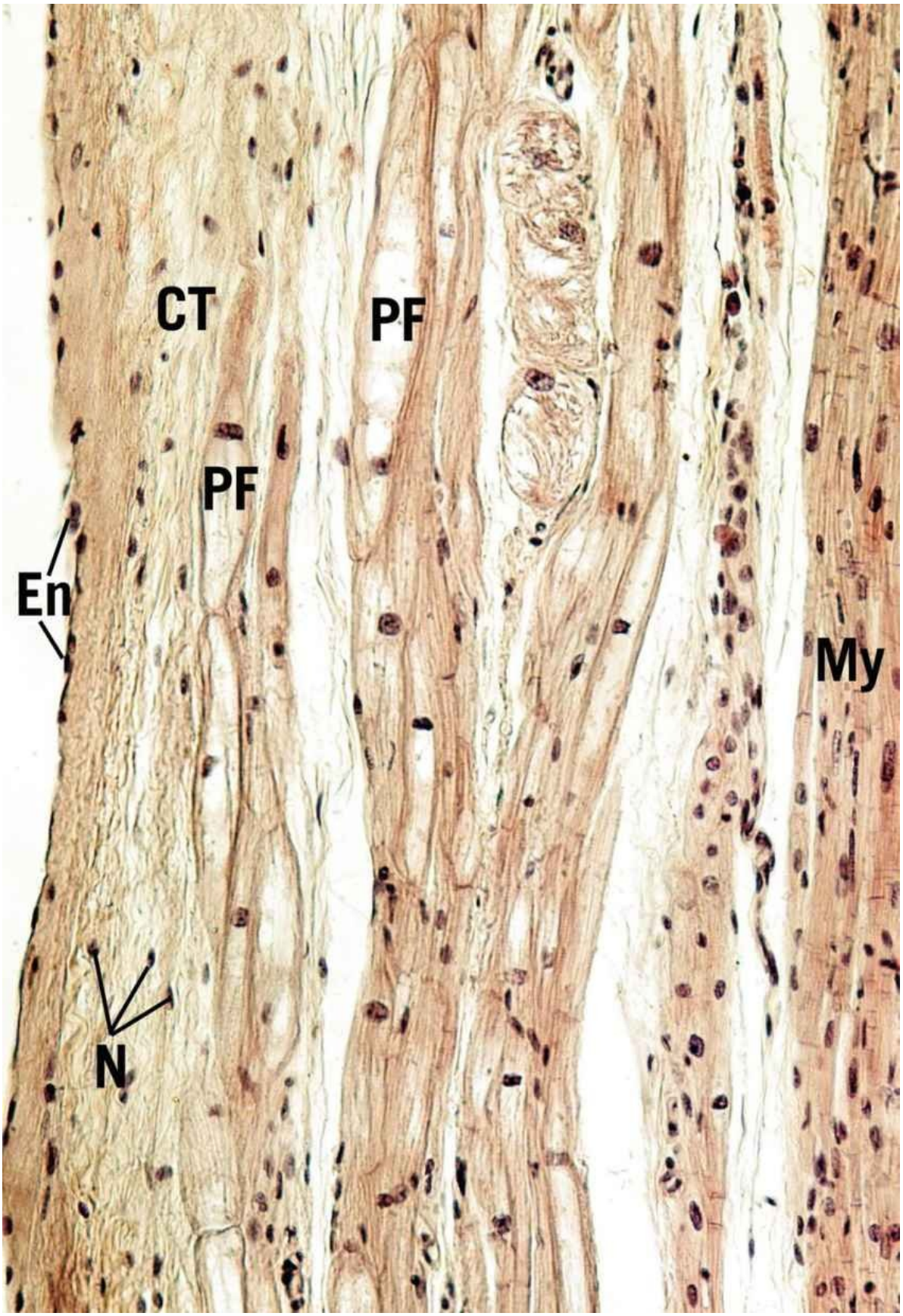
CT
PF
PF
En
My
N

FIGURE 1

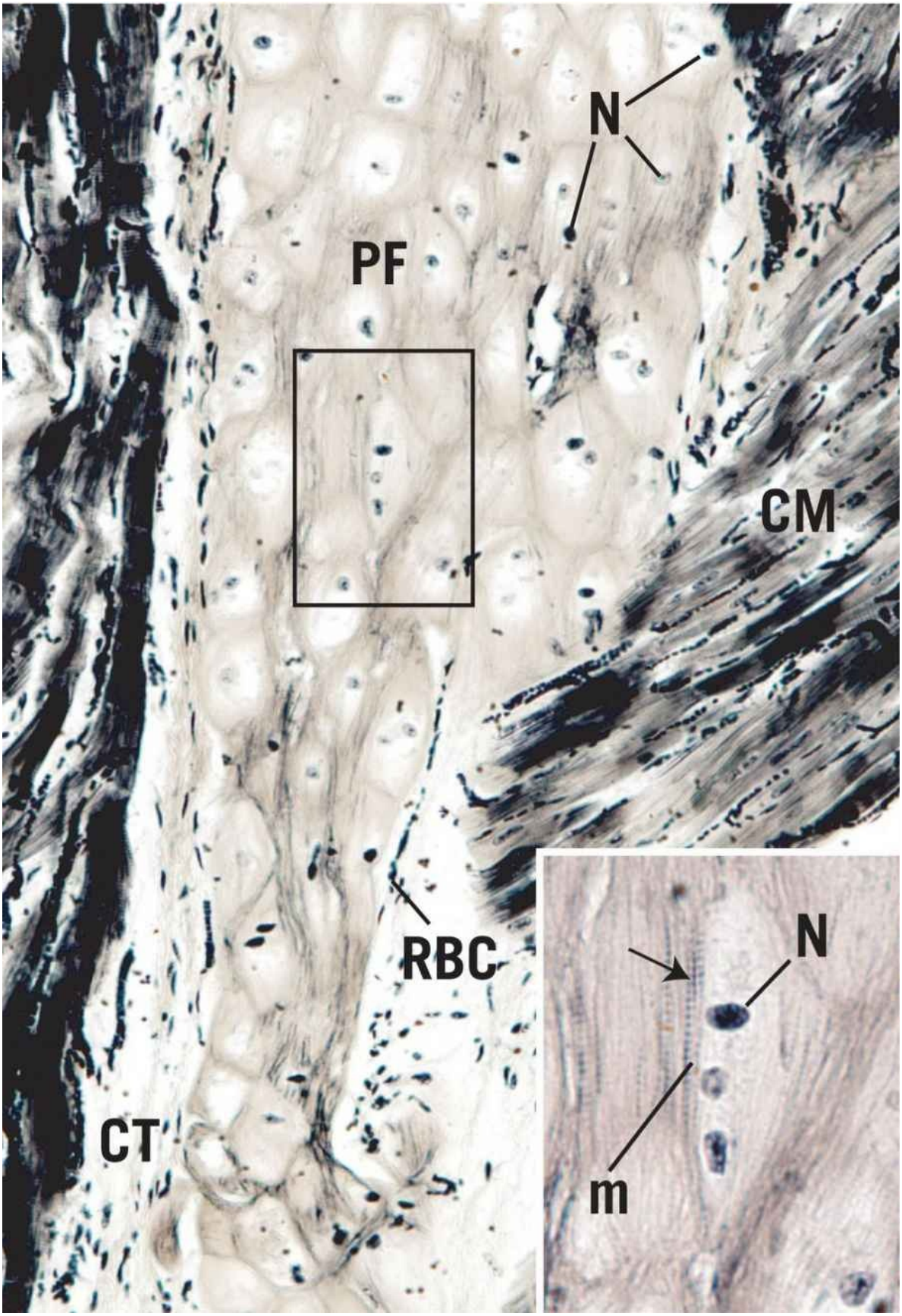
N
PF
CM
RBC
CT
N
m

FIGURE 2

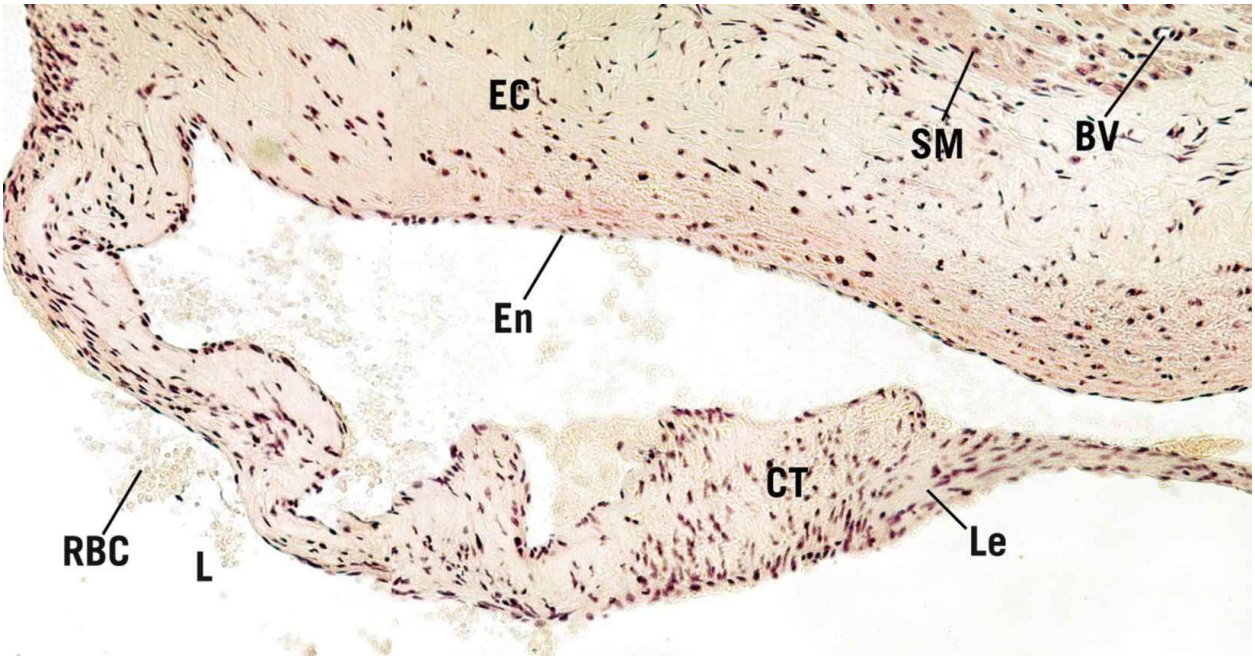

FIGURE 3

PLATE 8-5 Capillary, Electron Microscopy

FIGURE 1 Continuous capillary. x.s. Cardiac muscle. Mouse. Electron microscopy. ×29,330.

This electron micrograph of a continuous capillary in cross section was taken from mouse heart tissue. Observe that the section passes through the **nucleus** (N) of one of the endothelial cells constituting the wall of the vessel and that the lumen contains **red blood cells** (RBC). Note that the endothelial cells are highly attenuated and that they form tight junctions (*arrows*) with each other. *Arrowheads* point to pinocytotic vesicles that traverse the endothelial cell. The **lamina densa** (LD) and **lamina lucida** (LL) of the basal lamina are clearly evident.

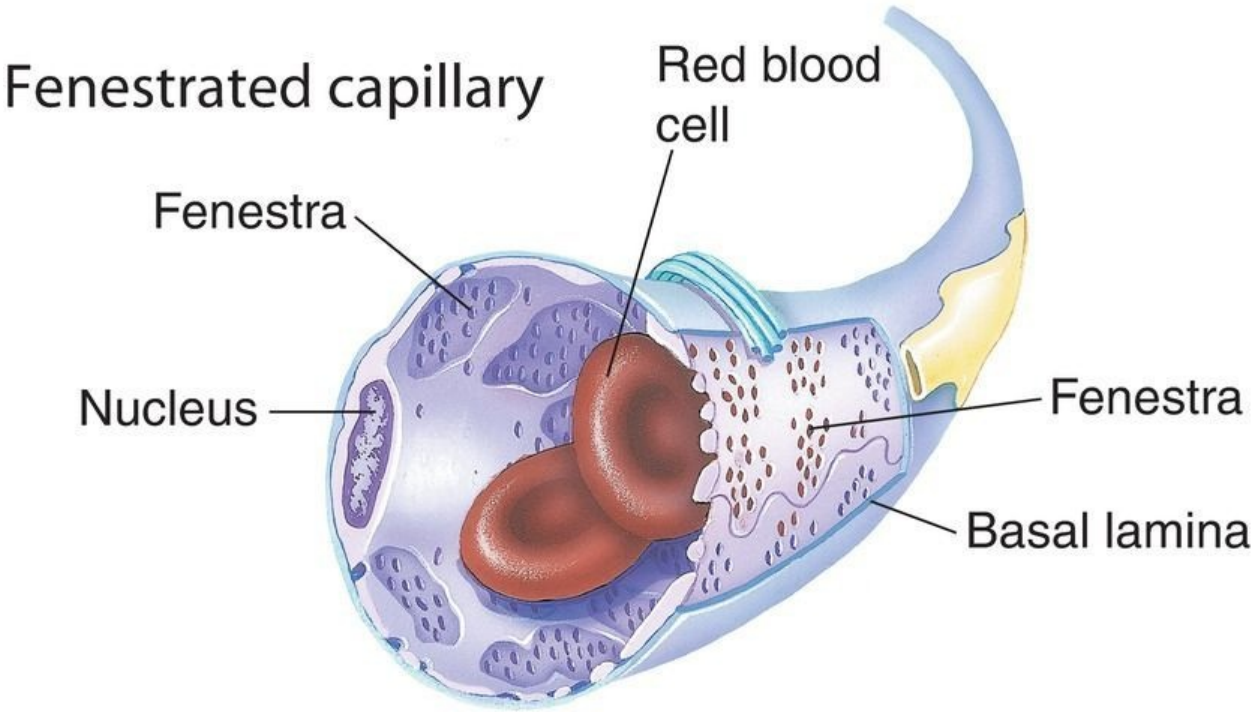
Fenestrated capillary
Red blood cell
Fenestra
Nucleus
Fenestra
Basal lamina

FIGURE 1

PLATE 8-6 Freeze Etch, Fenestrated Capillary, Electron Microscopy

FIGURE 1 Fenestrated capillary. Hamster. Electron microscopy. Freeze fracture. ×205,200.

This electron micrograph is a representative example of fenestrated capillaries from the hamster adrenal cortex, as revealed by the freeze-fracture replica technique. The parallel lines (*arrows*) running diagonally across the field represent the line of junction between two endothelial cells, which are presented in a surface view. Note that the numerous **fenestrae** (F), whose diameters range from 57 to 166 nm, are arranged in tracts, with the regions between tracts nonfenestrated. Occasional **caveolae** (Ca) are also present. (From Ryan U, Ryan J, Smith D, Winkler H. Fenestrated endothelium of the adrenal gland: freeze-fracture studies. Tissue Cell 1975;7:181–190.)

FIGURE 1

Selected Review of Histologic Images

REVIEW PLATE 8-1

FIGURE 1 Elastic artery. x.s. Aorta. Human. Elastic stain. Paraffin section. ×132.

This low-magnification image of a transverse section of the aorta displays the tunica intima and part of the tunica media. Note that the **tunica intima** (TI) is relatively thick, and the **lumen** (L) of the vessel is lined by a **simple squamous epithelium** (*arrowheads*) known as the endothelium. The **tunica media** (TM) is very thick and is separated from the tunica intima by the internal elastic lamina (not labeled in this photomicrograph). The **fenestrated membranes** (FM) and **nuclei** (N) of the smooth muscle cells are clearly evident.

FIGURE 2 Elastic artery. x.s. Aorta. Human. Elastic stain. Paraffin section. ×270.

This image is a higher magnification of the tunica intima and part of the tunica media of Figure 1. Observe that the **lumen** (L) of the aorta is lined by endothelium, composed of a **simple squamous epithelium** (*arrowhead*). The deepest portion of the **tunica intima** (TI) is the **internal elastic lamina** (IEL) that adjoins the **tunica media** (TM). Note the **nuclei** (N) of the smooth muscle cells of the tunica media.

FIGURE 3 Muscular artery. x.s. Human. Elastic stain. Paraffin section. ×132.

The **endothelium** (*arrowhead*), **subendothelial connective tissue** (*arrow*), and the **internal elastic lamina** (IEL) compose the **tunica intima** (TI). Note that the lumen (L) is encircled by the endothelium. Observe the thick smooth muscle layer and the well-defined **external elastic lamina** (EEL) of this muscular artery, which form the **tunica media** (TM). The collagenous connective tissue **tunica adventitia** (TA) houses the **vasa vasorum** (VV).

FIGURE 4 Medium-sized vein. x.s. Human. Paraffin section. ×270.

The cross section of this medium-sized vein displays the **lumen** (L) partly filled with blood. The **nuclei** (*arrows*) of the endothelial cells lining the vein bulge into the lumen. The smooth muscle cells of the **tunica media** (TM) stain much darker than the collagen fibers of the **tunica adventitia** (TA). As usual, the vein is surrounded by **adipose cells** (Ac) of the adipose tissue.

KEY

Ac	adipose cells	**L**	lumen	**TM**	tunica media
EEL	external elastic lamina	**N**	nucleus	**VV**	vasa vasorum
FM	fenestrated membranes	**TA**	tunica adventitia		
IEL	internal elastic lamina	**TI**	tunica intima		

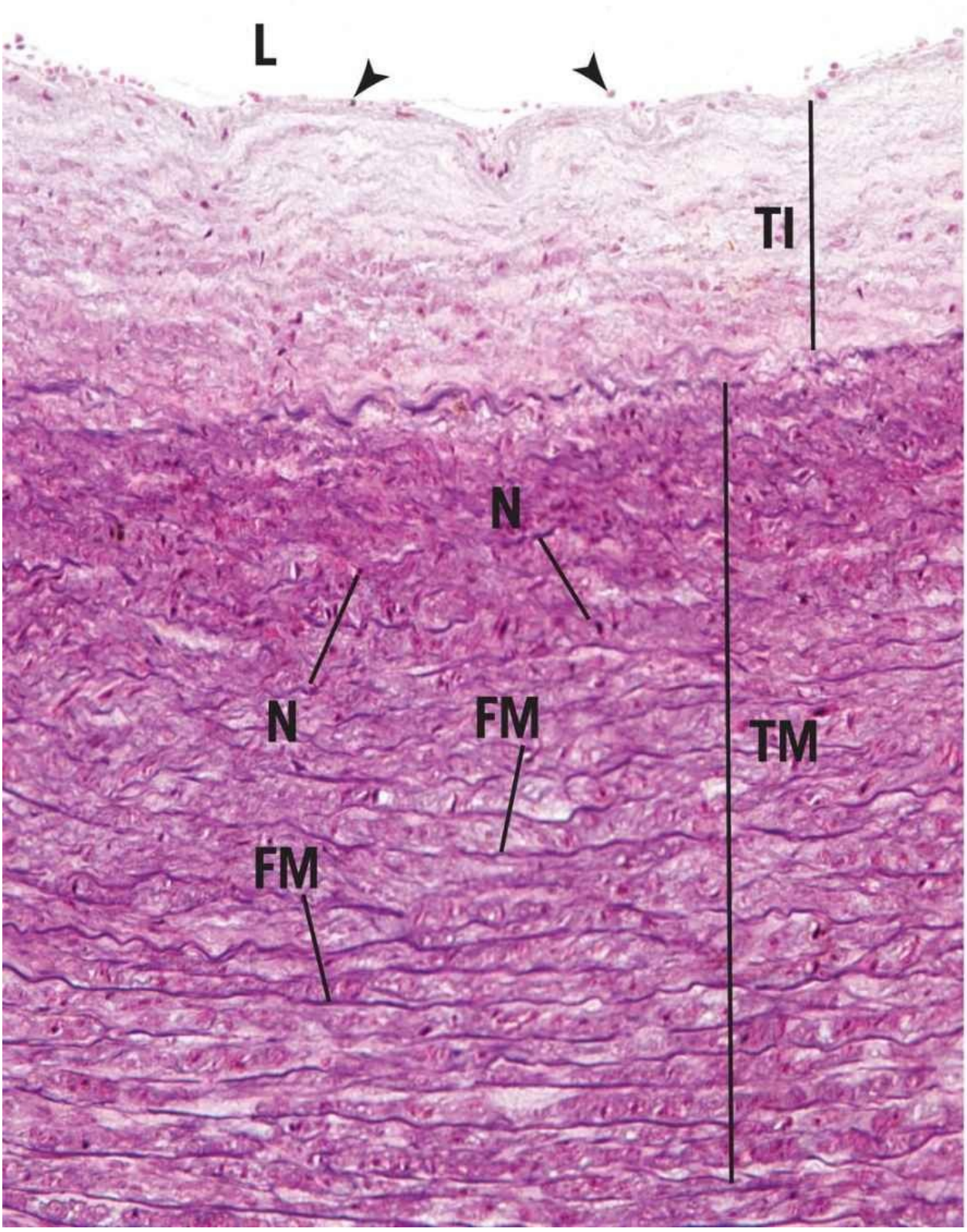
L
TI
N
N
FM
TM
FM

FIGURE 1

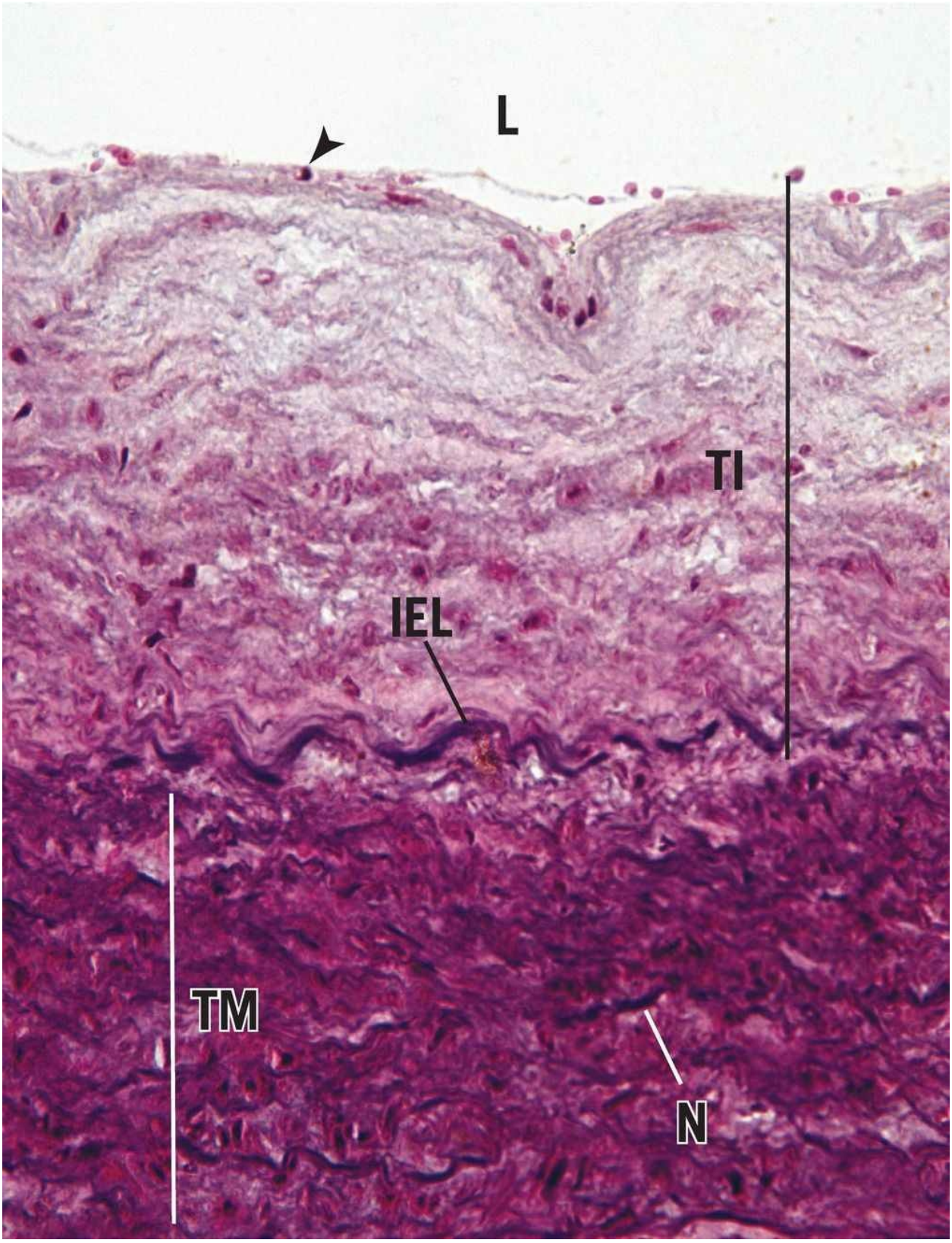

FIGURE 2

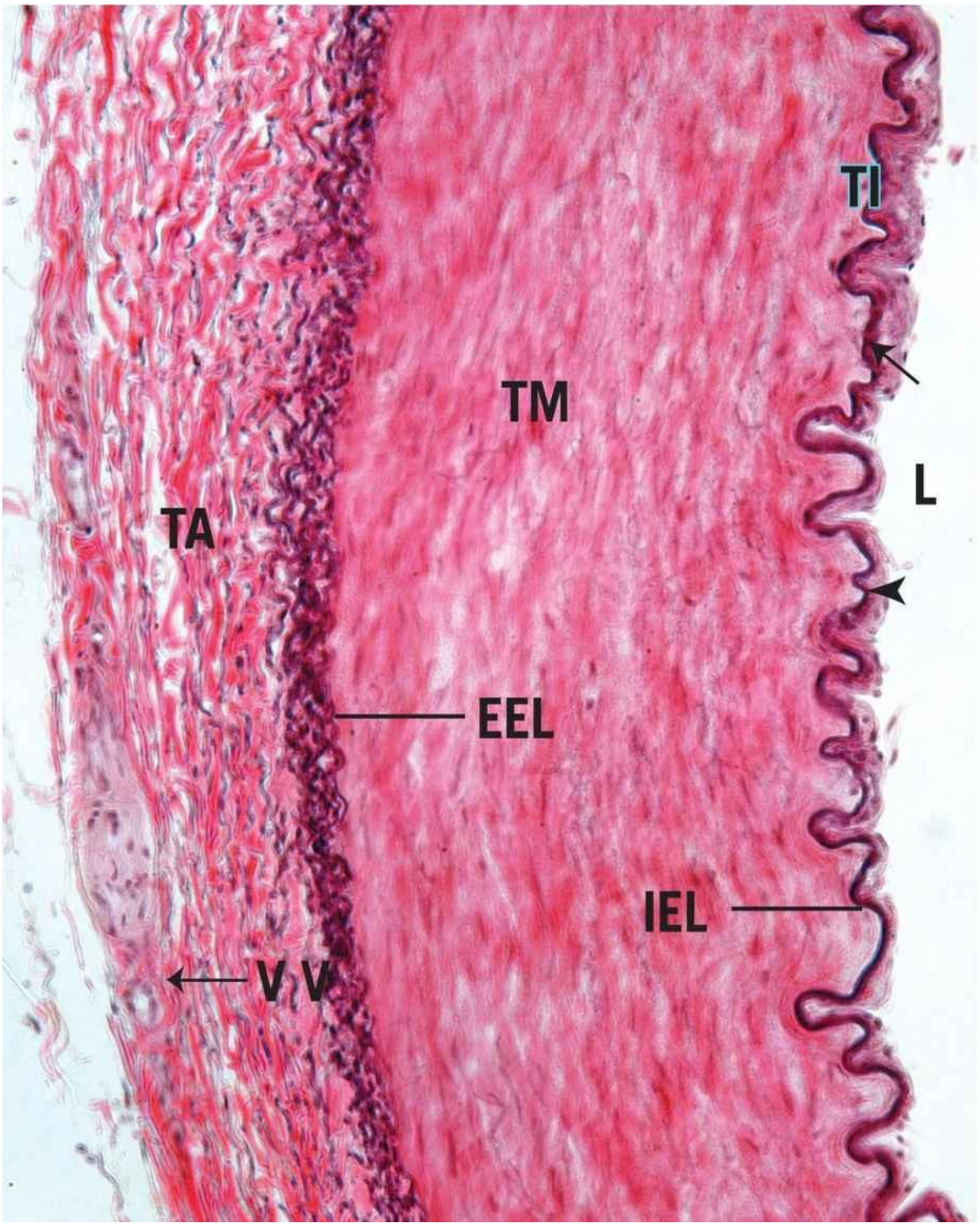

FIGURE 3

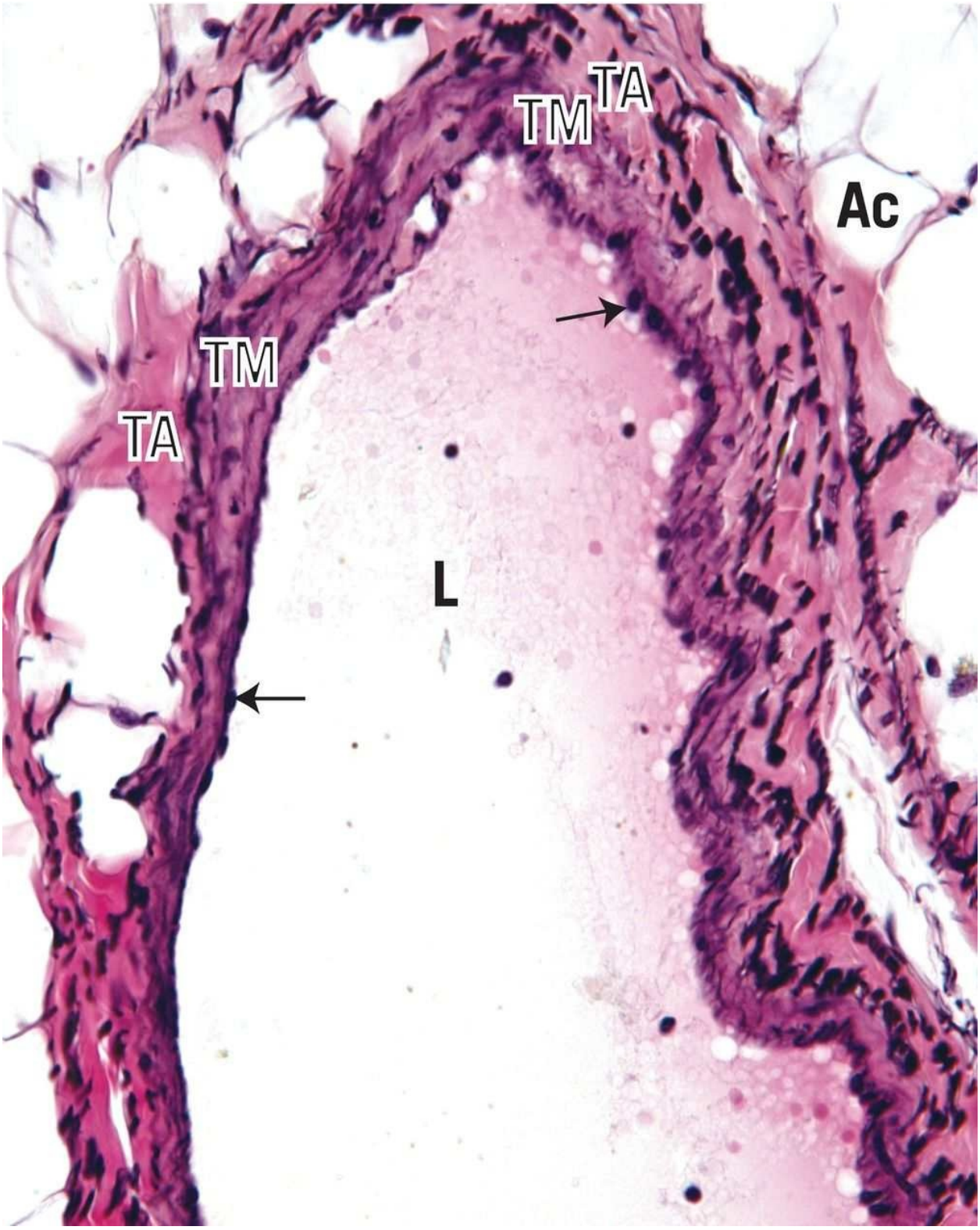

FIGURE 4

REVIEW PLATE 8-2

FIGURE 1 Arteriole and venule. x.s. Human. Elastic stain. Paraffin section. ×270.

Arterioles (Ar) and **venules** (Ve) are small vessels that are usually surrounded by **adipose tissue** (Ac). Note that the tunica intima of the arteriole has smooth muscle cells whose **nuclei** (N) are clearly evident. The connective tissue of the tunica adventitia stains lighter than the smooth muscle layer of the tunica media. The venule has a much larger lumen than does the arteriole, and its wall is much thinner than that of the arteriole. Note the **capillary** (Cap) in the upper half of the field.

FIGURE 2 Capillary. Cerebellum. Human. Paraffin section. ×540.

This is a section of the molecular layer of the cerebellum displaying the presence of numerous **capillaries** (Cap) in cross section and in longitudinal section. Note the presence of numerous **red blood cells** (RBC) as well as the endothelial cell **nuclei** (N) of these narrow vessels. Observe that the erythrocytes are the same width as the lumen of the capillary.

KEY

Ac	adipose tissue	**Cap**	capillary	**RBC**	red blood cell
Ar	arterioles	**N**	nucleus	**Ve**	venules

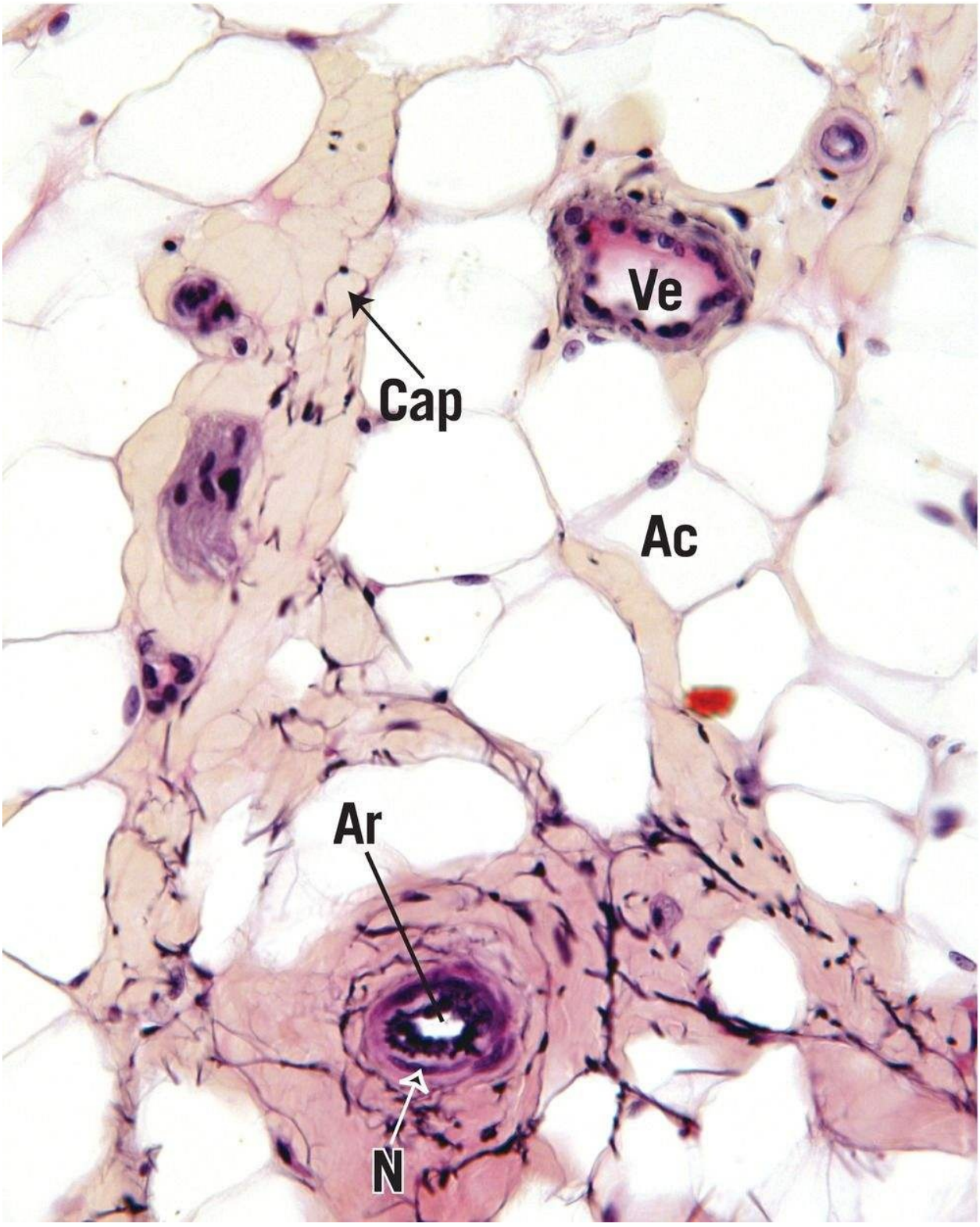

FIGURE 1

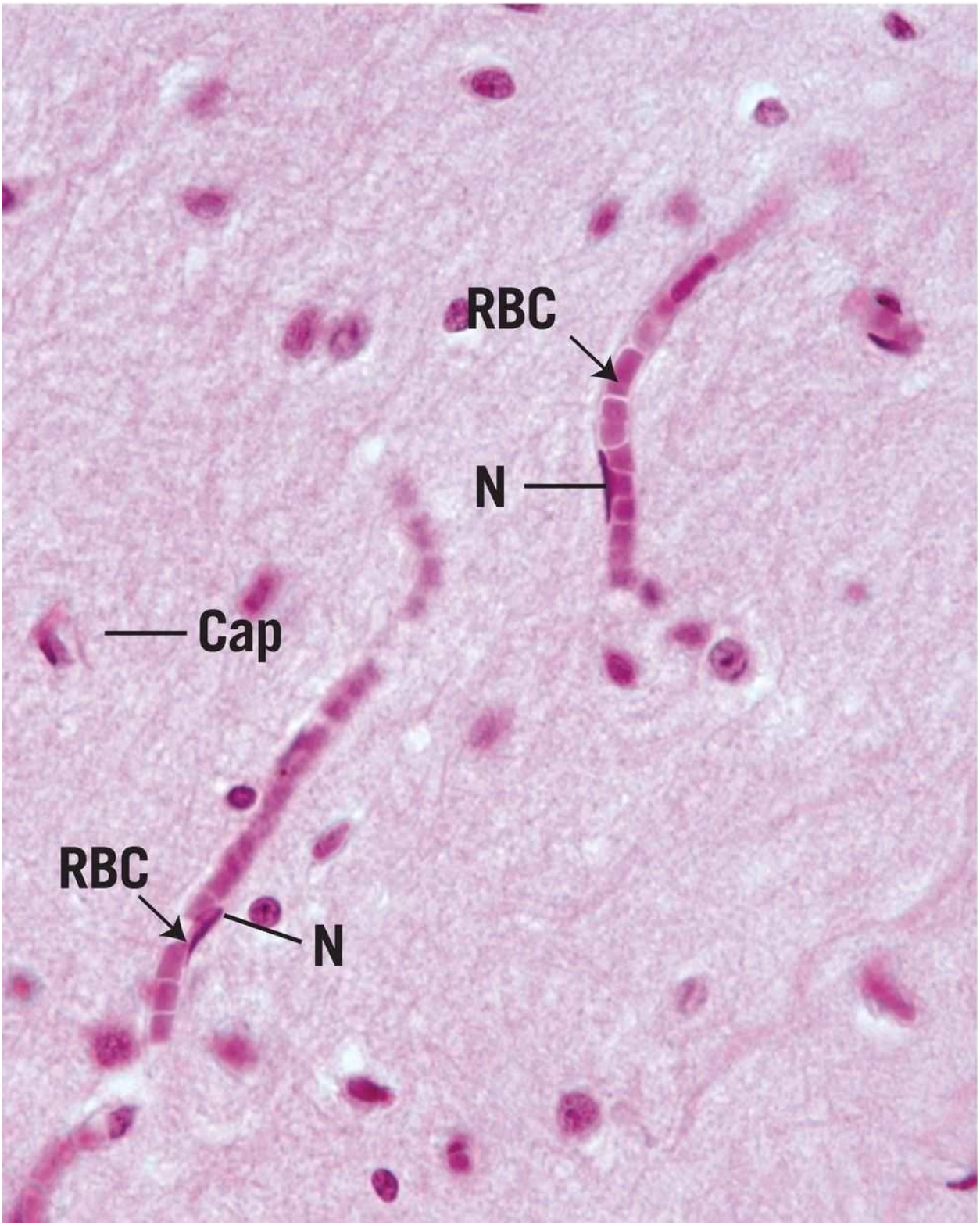

FIGURE 2

Summary of Histologic Organization

I. ELASTIC ARTERY (CONDUCTING ARTERY)

Among these are the **aorta**, **common carotid**, and **subclavian arteries**.

A. Tunica Intima

Lined by short, polygonal **endothelial cells**. The **subendothelial connective tissue** is fibroelastic and houses some longitudinally disposed smooth muscle cells. **Internal elastic lamina** is not clearly defined.

B. Tunica Media

Characterized by numerous **fenestrated membranes** (spiral to concentric sheets of fenestrated elastic membranes). Enmeshed among the elastic material are circularly disposed **smooth muscle cells** and associated **collagenous**, **reticular**, and **elastic fibers**.

C. Tunica Adventitia

Thin, **collagenous connective tissue** containing some **elastic fibers** and a few longitudinally oriented **smooth muscle cells**. **Vasa vasorum** (vessels of vessels) are also present.

II. MUSCULAR ARTERY (DISTRIBUTING ARTERY)

Among these are the named arteries, with the exception of the elastic arteries.

A. Tunica Intima

These are lined by polygonal-shaped, flattened **endothelial cells** that bulge into the lumen during vasoconstriction. The **subendothelial connective tissue** houses fine **collagenous fibers** and few longitudinally disposed **smooth muscle cells**. The **internal elastic lamina**, clearly evident, is frequently split into two membranes.

B. Tunica Media

Characterized by many layers of circularly disposed **smooth muscle cells**, with some **elastic**, **reticular**, and **collagenous fibers** among the muscle cells. The **external elastic lamina** is well defined.

C. Tunica Adventitia

Usually a very thick **collagenous** and **elastic tissue**, with some longitudinally oriented **smooth muscle fibers**. **Vasa vasorum** are also present.

III. ARTERIOLES

These are arterial vessels whose diameter is less than 100 μm.

A. Tunica Intima

Endothelium and a variable amount of **subendothelial connective tissue** are always present. The **internal elastic lamina** is present in larger arterioles but absent in smaller arterioles.

B. Tunica Media

The spirally arranged **smooth muscle fibers** may be up to three layers thick. An **external elastic lamina** is present in larger arterioles but absent in smaller arterioles.

C. Tunica Adventitia

This is composed of **collagenous** and **elastic connective tissues**, whose thickness approaches that of the tunica media.

IV. CAPILLARIES

Most **capillaries** in cross section appear as thin, circular profiles 8 to 10 μm in diameter. Occasionally, a fortuitous section will display an **endothelial cell nucleus**, a red blood cell, or, very infrequently, a white blood cell. Frequently, capillaries will be collapsed and not evident with the light microscope. **Pericytes** are usually associated with capillaries.

V. VENULES

Venules possess much larger lumina and thinner walls than corresponding arterioles.

A. Tunica Intima

Endothelium lies on a very thin **subendothelial connective tissue** layer, which increases with the size of the vessel. **Pericytes** are frequently associated with smaller venules.

B. Tunica Media

Absent in smaller venules, whereas in larger venules one or two layers of **smooth muscle cells** may be observed.

C. Tunica Adventitia

Consists of **collagenous connective tissue** with **fibroblasts** and some **elastic fibers**.

VI. MEDIUM-SIZED VEINS

A. Tunica Intima

The **endothelium** and a scant amount of **subendothelial connective tissue** are always present. Occasionally, a thin **internal elastic lamina** is observed. **Valves** may be evident.

B. Tunica Media

Much thinner than that of the corresponding artery but does possess a few layers of **smooth muscle cells.** Occasionally, some of the muscle fibers, instead of being circularly disposed, are longitudinally disposed. Bundles of **collagen fibers** interspersed with a few **elastic fibers** are also present.

C. Tunica Adventitia

Composed of **collagen** and some **elastic fibers**, which constitute the bulk of the vessel wall. Occasionally, longitudinally oriented **smooth muscle cells** may be present. **Vasa vasorum** is noted to penetrate even the **tunica media**.

VII. LARGE VEINS

A. Tunica Intima

Same as that of medium-sized veins but displays thicker **subendothelial connective tissue**. Some large veins have well-defined **valves**.

B. Tunica Media

Not very well defined, although it may present some **smooth muscle cells** interspersed among **collagenous** and **elastic fibers**.

C. Tunica Adventitia

Thickest of the three layers and accounts for most of the vessel wall. May contain longitudinally oriented **smooth muscle fiber bundles** among the thick layers of **collagen** and **elastic fibers**. **Vasa vasorum** are commonly present.

VIII. HEART

An extremely thick, muscular organ composed of three layers: **endocardium**, **myocardium**, and **epicardium**. The presence of **cardiac muscle** is characteristic of this organ. Additional structural parameters may include **Purkinje fibers**, thick **valves**, **atrioventricular** and **sinoatrial nodes**, as well as the **chordae tendineae** and the thick, connective tissue **cardiac skeleton**.

IX. LYMPHATIC VESSELS

Lymphatic vessels are either collapsed and therefore not discernible, or they are filled with lymph. In the latter case, they present the appearance of a clear, endothelial-lined space resembling a blood vessel. However, the lumina contain no **red blood cells**, though **lymphocytes** may be present. The **endothelium** may display **valves**.

CHAPTER 9

LYMPHOID TISSUE

CHAPTER OUTLINE

GRAPHICS

Graphic 9-1	Lymphoid Tissue p. 243
Graphic 9-2	Lymph Node, Thymus, and Spleen p. 244
Graphic 9-3	B Memory and Plasma Cell Formation p. 245
Graphic 9-4	Cytotoxic T-Cell Activation and Killing of Virally Transformed Cells p. 246
Graphic 9-5	Macrophage Activation by T_H1 Cells p. 247

TABLES

Table 9-1	Components of the Innate Immune System p. 233
Table 9-2	Toll-like Receptors p. 234
Table 9-3	Immunoglobulin Isotypes and Their Characteristics p. 235
Table 9-4	Thymic Epithelial Reticular Cells p. 237

PLATES

Plate 9-1	Lymphatic Infiltration, Lymphatic Nodule p. 248
Figure 1	Lymphatic infiltration
Figure 2	Lymphatic nodule
Figure 3	Lymphatic nodule
Figure 4	Lymphatic nodule
Plate 9-2	Lymph Node p. 250
Figure 1	Lymph node
Figure 2	Lymph node
Figure 3	Lymph node
Figure 4	Lymph node. Human. Silver stain
Plate 9-3	Lymph Node, Tonsils p. 252
Figure 1	Lymph node
Figure 2	Lymph node
Figure 3	Palatine tonsil. Human
Figure 4	Pharyngeal tonsil. Human
Plate 9-4	Lymph Node, Electron Microscopy (EM) p. 254
Figure 1	Popliteal lymph node (EM)
Plate 9-5	Thymus p. 256
Figure 1	Thymus. Human
Figure 2	Thymus
Figure 3	Thymus
Figure 4	Thymus
Plate 9-6	Spleen p. 258
Figure 1	Spleen. Human
Figure 2	Spleen
Figure 3	Spleen
Figure 4	Spleen. Human silver stain
Review Plate 9-1 p. 260	
Figure 1	Lymph node. Human adult. Paraffin section
Figure 2	Lymph node. Human adult. Paraffin section
Figure 3	Lymph node medulla. Human adult. Paraffin section
Figure 4	Palatine tonsil. Human. Paraffin section
Review Plate 9-2 p. 262	
Figure 1	Thymus. Human adult. Paraffin section
Figure 2	Thymus medulla. Human adult. Paraffin section
Figure 3	Spleen. Human. Paraffin section
Figure 4	Spleen. Human. Paraffin section

Lymphoid tissue forms the basis of the **immune system** of the body and is organized into **diffuse** and **nodular lymphatic tissues** (see Graphics 9-1 and 9-2). The **lymphocyte**, the principal cell of lymphoid tissue, is responsible for the proper functioning of the immune system. Although morphologically identical, small lymphocytes may be further identified according to function into three categories: null cells, B lymphocytes (B cells), and T lymphocytes (T cells). **Null cells** are composed of two categories of cells, namely, stem cells and natural killer (NK) cells. Stem cells are undifferentiated cells that will give rise to the various cellular elements of blood, whereas NK cells are cytotoxic cells that are responsible for the destruction of certain categories of foreign cells; they resemble cytotoxic T cells, but they do not have to enter the thymus to become mature killer cells. **B lymphocytes**, which mature into immunocompetent cells in bone marrow in mammals (bursa of Fabricius in birds), have the capability of transforming into plasma cells. **Plasma cells** possess the ability to manufacture humoral antibodies specific against a particular antigen. Antibodies, once released, bind to and thus inactivate the antigen. Additionally, the attachment of antibodies to antigens may enhance phagocytosis (opsonization) or precipitate complement activation, resulting in chemotaxis of neutrophils and even lysis of the invader.

T lymphocytes, potentiated in the thymus, do not produce antibodies; instead, they have the capacity of functioning in the cell-mediated immune response. It is the T lymphocytes that participate in the graft rejection phenomenon and in the elimination of virally transformed cells. Several subgroups of T and B lymphocytes exist; a discussion of these is found later in this chapter. Once a T lymphocyte becomes activated by the presence of an antigen, it releases **cytokines**, substances that activate macrophages, attract them to the site of antigenic invasion, and enhance their phagocytic capabilities. Frequently, T lymphocytes also assist B lymphocytes in the performance of their functions.

General Plan of the Immune System

The body protects itself against invading pathogens in three ways: (1) by the establishment of a physical barrier in the form of an epithelium that completely covers and lines the body, thus isolating it from the external milieu; (2) by invoking the **secondary defense system**, which is the **innate** (**nonspecific**) **immune system**; and (3) by calling upon the **tertiary defense system**, which is the **adaptive** (**specific**) **immune system**. The physical barrier is the **primary**

defense, but it can be damaged, and the opening in the barrier permits the entrance of pathogens into the subepithelial connective tissue, and it is then that the secondary and tertiary defense systems play their parts.

- The **innate immune system** is **nonspecific** in that it is not designed to combat a particular (i.e., a specific) antigen. It is an evolutionarily older system than its adaptive counterpart; it possesses no immunologic memory but acts in a rapid fashion in response to **pathogen-associated molecular patterns** (**PAMPs**) that are shared by most pathogenic invaders. The components of the innate immune system that recognize these PAMPs are listed in Table 9-1, and one of their components, the Toll-like receptors, are presented in Table 9-2.
- The **adaptive immune system** is **specific** and is distinguished by four primary characteristics: **immunological memory**, **immunological specificity**, **immunological diversity**, and the capability to **differentiate between self and nonself**.

Table 9-1 Components of the Innate Immune System

Component	Function
Complement	This series of blood-associated macromolecules combines in a predetermined order to form a membrane attack complex on the plasmalemmae of intravascular pathogens.
Toll-like receptors (TLR)	TLRs are a family of 15 or more integral proteins located on the plasmalemmae of dendritic cells, macrophages, and mast cells as well as in endosomal membranes. TLRs recognize extracellular pathogens as well as intracellular ligands formed due to cell injury and initiate responses to combat them. TLRs activate not only cells of the innate immune system but also those of the adaptive immune system. See Table 9-2 for some of their functions.
Mast cells	See Chapter 3.
Eosinophils	See Chapter 5.
Neutrophils	See Chapter 5.
Macrophages	Macrophages phagocytose foreign substances, breaking them down to epitopes (antigenic determinants). They present these epitopes on their cell surface in conjunction with major histocompatibility complex (MHC) molecules and other membrane-associated markers.
Natural killer (NK) cells	NK cells kill virally altered cells and tumor cells in a nonspecific and non–MHC-restricted manner. These cells become activated by the Fc portions of those antibodies that are bound to cell surface epitopes and thus kill these decorated cells by a procedure known as antibody-dependent cell-mediated cytotoxicity (ADCC).

Table 9-2 Toll-like Receptors

Location	Receptor pair	Function
Extracellular and intracellular	TLR1-TLR2	Binds to parasite proteins and bacterial lipoproteins
	TLR2-TLR2	Binds to bacterial wall peptidoglycans
	TLR2-TLR6	In gram-positive bacteria, binds to lipoteichoic acid; in fungi, it binds to zymosan
	TLR4-TLR4	In gram-negative bacteria, binds to lipopolysaccharides (lipoglycans) of the outer membranes
	TLR5-?*	Binds to the protein flagellin (principal constituent of bacterial flagella)
	TLR11-?*	Host recognition of *Toxoplasmosis gondii*
Intracellular only	TLR3-?*	Binds to double-stranded RNA of viruses
	TLR7-?*	Binds to single-stranded RNA of viruses
	TLR8-?*	Binds to single-stranded RNA of viruses
	TLR9-?*	Binds to viral and bacterial DNA
Unknown	TLR10-?*	Unknown
	TLR12-?*	Unknown
	TLR13-?*	Unknown
	TLR15-?*	Unknown

*Currently, TLR partner is unknown.
TLR, toll-like receptor.

It relies on the interactions of its primary cell components, lymphocytes and antigen-presenting cells, to effect a cell-mediated immune response against microorganism, foreign cells, and virally altered cells as well as to effect a humoral immune response, release of antibodies against antigens. **Antibodies** (**immunoglobulins**) are glycoproteins produced by plasma cells, and they form the principal armamentarium of the **humoral immune response**. These glycoproteins bind to those antigens for which they are specific, forming antibody-antigen complexes. Each antibody is composed of two heavy chains and two light chains and possesses a **constant region** and a **variable region**. The constant regions are the same for all antibodies of the same class (isotype), whereas the variable regions are identical in all antibodies against a specific antigen but differ from all other antibodies that are specific for different antigens. There are five **classes** (**isotypes**) of immunoglobulins: IgA, IgD, IgE, IgG, and IgM (see Table 9-3). The heavy chains of these isotypes differ from one another in their amino acid composition.

Table 9-3 Immunoglobulin Isotypes and Their Characteristics

Class	Cytokines*	Binding to Cells	Biological Characteristics
IgA Secretory immunoglobulin	TgF-β	Forms temporary attachment to epithelial cells as it is being secreted	IgA is secreted as a dimer, which is protected by its secretory component, into saliva, tears, bile, gut lumen, nasal discharge, and milk (providing passive immunity for infants), and it provides protection against pathogens and invading antigens.
IgD Reaginic antibody		B-cell plasmalemma	The presence of IgD on B-cell plasma membranes permits them to recognize antigens and initiate an immune response by inducing B cells to differentiate into plasma cells.
IgE Reaginic antibody	IL-4 and IL-5	Plasmalemmae of mast cells and basophils	When antigens bind to IgE antibodies attached to mast cell and basophil plasma membranes, the binding prompts the release of pharmacological agents from these cells initiating the immediate hypersensitivity response.
IgG Serum immunoglobulin	IFN-γ, IL-4, and IL-6	Neutrophils and macrophages	IgG is a serum antibody that crosses the placental barrier protecting the fetus (passive immunity). In the bloodstream, IgG binds to antigenic sites on invading microorganisms, opsonizing these pathogens so that neutrophils and macrophages can phagocytose them. NK cells are activated by IgG thereby initiating ADCC.
IgM First to be formed in immune response		Although a pentamer, monomeric form binds to B cells	The pentameric form activates the complement system.

*Cytokines responsible for switching to this isotope.
ADCC, antibody-dependent cell-mediated cytotoxicity; IFN, interferon; IL, interleukin; NK, natural killer.

Diffuse Lymphoid Tissue

Diffuse lymphoid tissue occurs throughout the body, especially under wet epithelial membranes, where the loose connective tissue is infiltrated by lymphoid cells, namely, lymphocytes, plasma cells, macrophages, and reticular cells. Therefore, these are referred to as **mucosa-associated lymphoid tissue** (**MALT**).

- MALT is particularly evident in the lamina propria of the digestive tract and in the subepithelial connective tissue of the respiratory tract, where they are known as:
  - **gut-associated lymphoid tissue** (**GALT**) and
  - **bronchus-associated lymphoid tissue** (**BALT**), respectively.

It may be noted that the lymphoid cells are not arranged in any particular pattern but are scattered in a haphazard manner. Frequently, lymphoid nodules, transitory structures that are a denser aggregation of lymphoid tissue composed

mainly of lymphocytes, may be observed. Lymphoid nodules may be **primary** or **secondary**, where the secondary lymphoid nodules present the characteristic appearance of a lighter **germinal center** and a darker, peripherally located **corona**. The germinal centers are sites of lymphocyte production, whereas the corona is composed mostly of newly formed B lymphocytes.

Lymph Nodes

Lymph nodes are ovoid- to kidney-shaped organs through which lymph is filtered by exposure to large numbers of lymphoid cells (see Graphic 9-2).

- They possess a **convex surface**, which receives afferent lymph vessels.
- They also possess a **hilum**, where blood vessels leave and enter and efferent lymph vessels leave and drain lymph from the organ.
- Lymphocytes enter lymph nodes via the **afferent lymph vessels** as well as via arterioles that penetrate the lymph node at the hilum, travel to the paracortex within connective tissue trabeculae, and form **high endothelial vessels** (postcapillary venules).

Each lymph node has a dense, irregular, collagenous connective tissue **capsule** and septa, derived from the capsule, subdividing the cortex into incomplete compartments. Attached to the septa and the internal aspect of the capsule is a network of reticular tissue and associated reticular cells that act as a framework for housing the numerous free and migratory cells, mostly lymphocytes, antigen-presenting cells, and macrophages, occupying the organ.

- The **cortex** of the lymph node houses the capsular and cortical sinuses, as well as lymphoid nodules (both primary and secondary), composed mainly of **B lymphocytes**, **APCs**, **macrophages**, and **reticular cells**.
- Between the cortex and the medulla is the **paracortex**, populated by **T lymphocytes, APCs, and macrophages**.
- The **medulla** consists of **medullary cords** and **medullary sinusoids**.
    - The **medullary cords** are composed mainly of **T cells**, **B cells**, and **plasma cells** that arise in the cortex and paracortex and migrate into the medulla.
    - The **medullary sinusoids** are continuous with the capsular and cortical sinuses.
        - T cells and B cells enter the sinusoids and leave the lymph node via

efferent lymph vessels.

Additional cell components of lymph nodes are some **granulocytes**. Aside from functioning in the maintenance and production of immunocompetent cells, lymph nodes also filter lymph.

- The **filtering procedure** is facilitated by the elongated processes of **reticular cells** that span the sinuses of the node and thus disturb and retard lymph flow, providing more time for the resident macrophages to phagocytose antigens and other debris.

Tonsils

Tonsils are aggregates of more or less **encapsulated lymphoid tissue** situated at the entrances to the oral pharynx and to the nasal pharynx. Participating in the formation of the **tonsillar ring** are the:

- **palatine,**
- **pharyngeal,** and
- **lingual tonsils.**

These structures produce antibodies against the numerous antigens and microorganisms that abound in their vicinity.

Spleen

The **spleen** is the largest lymphoid organ of the body (see Graphic 9-2). Its principal functions are to filter blood, phagocytose senescent red blood cells and invading microorganisms, supply immunocompetent **T** and **B lymphocytes**, and manufacture **antibodies**. Unlike lymph nodes, the spleen is not divided into cortical and medullary regions nor is it supplied by afferent lymphatic vessels. Blood vessels enter and leave the spleen at its hilum and travel within the parenchyma via trabeculae derived from its connective tissue capsule.

The spleen is subdivided into white and red pulps, where:

- The **white pulp** is composed of lymphoid tissue that is arranged in a specific fashion, either as **periarterial lymphatic sheaths** (**PALS**) composed of T lymphocytes or as **lymphoid nodules** (both primary and secondary) consisting of B lymphocytes.
- The **red pulp** consists of **pulp cords** (**of Billroth**) interposed between a

spongy network of **sinusoids** lined by unusual elongated endothelial cells displaying large intercellular spaces, supported by a thick, discontinuous, hoop-like basement membrane. Reticular cells and reticular fibers associated with these sinusoids extend into the pulp cords to contribute to the cell population that consists of **macrophages**, **plasma cells**, and extravasated blood cells.

- A region of smaller sinusoids forms the interface between the white and red pulps, and this interface is known as the **marginal zone**. Capillaries arising from the central arteries deliver their blood to sinusoids of the marginal zone, which is rich in arterial vessels and avidly phagocytic macrophages. APCs of the marginal zone monitor this blood for the presence of antigens and foreign substances.

Understanding splenic organization depends on appreciating the vascular supply of the spleen.

- The splenic artery entering at the hilum is distributed to the interior of the organ via trabeculae as trabecular arteries.
- On leaving a trabecula, the vessel enters the parenchyma to be surrounded by the periarterial lymphatic sheath and occasional lymphoid nodules and is termed the central artery.
- **Central arteries** enter the red pulp by losing their periarterial lymphatic sheath and subdivide into numerous small, straight vessels known as **penicillar arteries.**
- **Penicillar arteries** possess three regions: **pulp arterioles**, **sheathed arterioles**, and **terminal arterial capillaries**. Whether these terminal arterial capillaries drain directly into the sinusoids (closed circulation) or terminate as open-ended vessels in the pulp cords (open circulation) has not been determined conclusively; however, in humans, the open circulation is believed to predominate.
- It is during this passage of red blood cells from the splenic cords into the sinusoids that damaged and aging red blood cells are eliminated.
- Sinusoids are drained by pulp veins, which lead to trabecular veins and eventually join the splenic vein.

Thymus

The **thymus** is an endodermally derived, bilobed, encapsulated lymphoid organ

located in the mediastinum, overlying the great vessels of the heart (see Graphic 9-2). The thymus attains its greatest development shortly after birth, but subsequent to puberty, it begins to **involute** and becomes infiltrated by adipose tissue; however, even in the adult, the thymus retains its ability to form a reduced number of T lymphocytes. The thin connective tissue capsule of the thymus sends septa deep into the organ, incompletely subdividing it into lobules.

The thymus possesses no lymphoid nodules; instead, it is divided into an:

- outer darker staining **cortex**, composed of **epithelial reticular cells**, **macrophages**, and **small T lymphocytes** (**thymocytes**), and an
- inner lighter staining **medulla** consisting of **large T lymphocytes**, **epithelial reticular cells**, and **thymic** (**Hassall's**) **corpuscles** (see Table 9-4).

Table 9-4 Thymic Epithelial Reticular Cells

Cell Type	Location	Function
Type I	Cortex	Surrounds blood vessels and isolates cortex from capsule and septa thus aiding in the formation of the blood-thymus barrier
Type II	Midcortex	Form a boundary around and present MHC I, MHC II, and self-antigen molecules to thymocytes
Type III	Corticomedullary junction	Present MHC I, MHC II, and self-antigen molecules to thymocytes
Type IV	Corticomedullary junction	Isolate type III epithelial reticular cells from the medulla
Type V	Medulla	Form the cellular scaffolding of the medulla
Type VI	Medulla	Form Hassall's corpuscles; release the cytokine thymic stromal lymphopoietin responsible for T reg cell formation

The major functions of the thymus are the formation, potentiation, and destruction of T lymphocytes in the following manner.

- Immunoincompetent (immature) **T-lymphocyte precursors** enter the corticomedullary junction of the thymus, where they become known as **thymocytes**, migrate to the **outer cortex** where they are activated by cytokines released by epithelial reticular cells to express certain **T-cell markers**.
- The markers that thymocytes express do ***not*** include CD4, CD8, or the CD3-TCR complex and become known as **double-negative thymocytes**. These cells migrate into the inner cortex and express **pre-TCRs** (**pre–T-cell receptors**) that trigger their propagation.
- The progenies of the pre–TCR-bearing thymocytes express ***both*** CD4 and CD8 molecules as well as a limited number of CD3-TCR molecules and are known as **double-positive thymocytes**.

- Cortical epithelial reticular cells assess if double-positive thymocytes are able to recognize **self MHC-self epitope complexes**. About 90% of double-positive thymocytes are unable to recognize these complexes, and they undergo apoptosis. The remaining 10% of these double-positive thymocytes that do recognize the self MHC-self epitope complexes mature, express many more TCRs, and lose either CD8 or CD4 molecules from their cell surface.
- Thymocytes that express many TCRs and either CD4 or CD8 molecules are known as **single-positive thymocytes**, which pass through the corticomedullary border to enter the **medulla**.
- **Dendritic cells** and **epithelial reticular cells** of the medulla assess the abilities of single-positive thymocytes to initiate an immune response against the self.
- Single-positive thymocytes that can initiate an immune response against the self undergo apoptosis (**clonal deletion**) due to the effect of **thymic stromal lymphopoietin**, released by epithelial reticular cells of Hassall's corpuscles. Single-positive thymocytes that are unable to attack the self are released from the thymus as **naïve T lymphocytes**. These naïve T cells migrate to the secondary lymphoid organs to set up clones of T cells.

Blood vessels gain entrance to the medulla by traveling in the connective tissue septa, which they exit at the corticomedullary junction, where they provide capillary loops to the cortex.

- The **capillaries** that enter the cortex are the continuous type and are surrounded by epithelial reticular cells that isolate them from the cortical lymphocytes, thus establishing a **blood-thymus barrier**, providing an antigen-free environment for the potentiation of the immunocompetent T lymphocytes.
- The blood vessels of the medulla are not unusual and present no blood-thymus barrier.
- The thymus is drained by **venules** in the medulla, which also receives blood from the cortical capillaries.
- **Epithelial reticular cells** form a specialized barrier between the cortex and medulla to prevent medullary material from gaining access to the cortex.

Histophysiology

I. THE IMMUNE RESPONSE

The immune system relies on the interactions of its primary cell components, lymphocytes and antigen-presenting cells, to effect an immune response. These responses are meticulously controlled and directed, but a complete description of the mechanisms of their actions is beyond the purposes of this *Atlas*. Therefore, only the salient features of the mechanisms of the immune process will be described.

A. Cells of the Adaptive and Innate Immune Systems

The cells of the adaptive and innate immune systems may be subdivided into five major categories, clones of T lymphocytes, clones of B lymphocytes, NK cells, antigen-presenting cells, and macrophages. A **clone** is a small population of identical cells each of which is capable of recognizing and responding to one specific (or very closely related) **epitope** (antigenic determinant). Resting T and B cells become activated if they come in contact with the specific epitope and certain cytokines. These activated cells proliferate and differentiate into **effector cells**. **Antigen-presenting cells**, such as macrophages, participate in the immune process by phagocytosing foreign substances, breaking them down to epitopes. They present these epitopes on their cell surface in conjunction with **major histocompatibility complex molecules** (**MHC molecules**) and other membrane-associated markers. It should be noted that in humans MHC molecules are also referred to as **human leukocyte antigen molecules** (**HLA molecules**). When an antigen/pathogen is encountered for the first time, the immune response (**primary response**) is slower and less intense than when the same antigen/pathogen is encountered a second time (**secondary response** also referred to as **anamnestic response**).

1. B Lymphocytes

B lymphocytes (B cells) are formed and become immunocompetent in the bone marrow where they go from being a pre-B cell to a transitional B cell, which enters the spleen to differentiate into a mature B cell. These mature cells then enter the general circulation, establish clones whose members seed various lymphoid organs, and are responsible for the humoral immune response. As the B cell is becoming immunocompetent, it manufactures IgM or IgD and places them on their cell membrane (as surface immunoglobulins, SIGs) in such a

fashion that the epitope binding sites are located in the extracellular space and the Fc moiety of the SIGs is embedded in the plasmalemma in association with two pairs of integral proteins, Igβ and Igα. The SIGs of a particular B cell target the same epitope. Unlike T cells, B cells have the capability of acting as antigen-presenting cells and present their MHC II-epitope complex to T_H1 cells.

When the newly formed B cell binds to its epitope, the Igβ and Igα transduce the information and the mature B cell becomes **activated**. Although there are a number of different B-cell populations (B-1 B cells, B-2 B cells, B memory cells, spleen follicular B cells, and spleen marginal zone B cells), only **B-2 B cells** (or for the sake of simplicity merely **B cells**), which form the predominant B cell population, and **B memory cells** are described in this Atlas. For more information about B cells, the reader is encouraged to consult one of the many immunology textbooks.

a. ***B cells*** display CD40 molecules on their cell membranes, which allow these cells to communicate with a particular population of T helper cells (T_H2 cells) inducing these T cells, generally *during a primary response*, to release cytokines that not only prompt these B cells to form B memory cells and plasma cells but also to instruct the B cells to manufacture the explicit type of immunoglobulins (known as **isotype switching**) that are required to battle the specific pathogen that triggered the immune reaction.

Additionally, B cells display class II MHC molecules on their cell membranes with which they can present **epitopes** to T_H1 cells, generally *during a secondary response*. As they present the MHC II-epitope complex to the T_H1 cell, they also release the cytokine IL-12 that triggers the T_H1 cell to undergo mitosis and to release cytokines that induces the proliferation and differentiation of the B cell into plasma cells and B memory cell.

Plasma cells are differentiated cells that do not possess surface immunoglobulins but are “antibody factories” that synthesize and release an enormous number of identical copies of the same antibody (the **humoral response**) that is specific against a particular epitope (although it may cross-react with similar epitopes).

b. ***B memory cells*** are long-lived, circulating cells that are added to and increase the number of cells of the original clone. Similarly, it is this increase in the size of the clone that is responsible for the **anamnestic response** against a subsequent encounter with the same antigen. Antibodies, once released, bind to a specific antigen. In some instances, binding inactivates the antigen, whereas in

others, the attachment of antibodies to antigens may enhance phagocytosis (opsonization) or activate the complement cascade, resulting in chemotaxis of neutrophils and, frequently, lysis of the invader.

2. T Lymphocytes

T lymphocytes (**T cells**) are *immunoincompetent* until they enter the cortex of the thymus. Here, under the influence of the cortical environment, they express their **T-cell receptors** and **cluster of differentiation markers** (CD2, CD3, CD4, CD8, and CD28) and become immunocompetent. Once immunocompetent, the T cells enter the medulla of the thymus or are killed if they are committed against the self. In the medulla, they will lose *either* their CD4 *or* their CD8 markers and thus develop into **$CD8^+$** or **$CD4^+$ cells**, respectively. These cells enter into blood vessels of the thymic medulla to become members of the circulating population of lymphocytes.

T cells encompass several categories of cells that are responsible not only for the **cell-mediated immune response**, but also for inducing the **humorally mediated response** of B cells to **thymic-dependent antigens**. In order to be able to perform their functions, T cells possess characteristic integral membrane proteins on their cell surfaces. One of these is the **T-cell receptor** (TCR), which has the capability of recognizing that particular epitope for which the cell is genetically programmed; however, T cells can recognize only those epitopes that are bound to MHC molecules present on the surface of **antigen-presenting cells**. Thus, T cells are said to be **MHC restricted**. It should be stressed that although TCRs are analagous to immunoglobulins, they are always bound to the T-cell plasma membrane and are not secreted. It should be noted that T cells always act by contacting other cells they do not act at a distance. Once a T lymphocyte becomes activated by contacting an antigen-presenting cell bearing the proper signals, it releases cytokines, substances that activate macrophages, attract them to the site of antigenic invasion, and enhance their phagocytic capabilities. Frequently, T lymphocytes also assist B lymphocytes to amplify and modulate their immune response. The major interactions among T cells, B cells, and antigen-presenting cells are illustrated in Graphics 9-3, 9-4, and 9-5.

There are three general categories of T cells, naïve T cells, memory T cells, and effector T cells.

a. ***Naïve T cells*** are immunologically competent and possess CD45RA molecules on their plasma membrane, but they have to become activated before they can function as T cells. Activation involves the interaction of the naïve T cell's T-cell receptor-CD3 complex with the MHC-epitope complex of antigen-

presenting cells, as well as the interaction of the T cell's CD28 molecule with the antigen-presenting cell's B7 molecule. The activated naïve T cell enters the cell cycle and forms memory T cells and effector T cells.

b. ***Memory T cells*** are the progeny of activated T cells that undergo mitotic activity during an antigenic challenge. These cells are long-lived, circulating cells that display CD45RA molecules on their plasmalemma and are added to thereby increasing the number of cells of the original clone. It is this increase in the size of the clone that is responsible for the **anamnestic response** (a more rapid and more intense secondary response) against another encounter with the same antigen. Two categories of memory T cells are known, those that possess CR7 molecules (CR7+) on their plasmalemma (**central memory T cells** [**TCM**]) and those that do not have CR7 molecules (CR7−) on their plasmalemma (**effector T memory cells** [**TEM**]). TCMs express IL-12 receptors on their cell membranes and reside in the lymph node **paracortex** (T-cell–rich zone of the lymph node). When TCMs contact the proper antigen-presenting cell, the APC releases IL-12, which binds to the IL-12 receptor of the TCM causing it to transform itself into a TEM. The newly formed TEMs travel to the region of inflammation and undergo a rapid course of cell divisions to form effector T cells.

c. ***Effector T cells*** are immunocompetent descendant of TEM cells that have the ability to initiate an immune response. There are three categories of effector T cells: T helper cells (T_H cells), cytotoxic T lymphocytes (CTLs, T killer cells), and regulatory T cells (Treg cells); there is an additional type of T cells, known as natural T killer cells.

I. T helper cells are subdivided into five categories, **T_H0, T_H1, T_H2, T_H17, and $T_H\alpha\beta$**; they are all $CD4^+$ cells. T_H0 cells enter the cell cycle and can give rise to T_H1 and T_H2 cells.

T_H1 cells produce and release the cytokines interleukin-2, interferon-γ, and tumor necrosis factor-α. They have an essential role in the initiation of the cell-mediated immune response and in the destruction of intracellular pathogens as well as in B cell response.

T_H2 cells produce and release interleukins 4, 5, 6, 9, 10, and 13 that, among other roles, induce B cells to proliferate and differentiate into **plasma cells** that produce antibodies. Additionally, T_H2 cells initiate the reaction against parasites and mucosal infections.

T_H17 cells release interleukin-17, a cytokine that recruits neutrophils to the site of interest and enhances their phagocytic capabilities.

T_Hαβ cells release interleukin-10, a cytokine that induces NK cells to kill virally altered cells.

II. Cytotoxic T lymphocytes are $CD8^+$ cells that also express T-cell receptors and CD3 on their cell membranes. Upon contacting the proper **class I MHC-epitope complex** displayed by antigen-presenting cells and having been activated by interleukin-2, they enter the cell cycle to form **cytotoxic T lymphocytes** (**CTLs**). These newly formed cells kill foreign and virally transformed self cells by secreting **perforins** and **fragmentins** and by expressing CD95L (the **death ligand**) on their plasmalemma, which activates CD95 (**death receptor**) on the target cell's plasma membrane that drives the target cell into apoptosis.

III. Regulatory T cells (Treg cells) are $CD4^+$ cells that function in the suppression of the immune response. There are two types of T regulatory cells, **natural Treg cells** whose TCR binds to antigen-presenting cells and thus suppresses the immune response and the **inducible Treg cells** that release cytokines that inhibit the formation of T_H1 cells and in that way suppress the immune response.

IV. Natural T killer cells (not to be confused with NK cells) are similar to NK cells in that they act in a rapid fashion, but they have to enter the cortex of the thymus to become immunocompetent. They are quite unusual because their T-cell receptors have the ability to recognize **lipid antigens** that are complexed to CD1 molecules on the antigen-presenting cell's surface.

3. Natural Killer Cells

Natural killer cells (NK cells) are members of the **null cell** category of lymphocytes. NK cells do not have the cell surface determinants typical of T or B cells, and they are immunocompetent as soon as they are formed in the bone marrow. These cells kill virally altered cells and tumor cells in a **nonspecific** manner, and they are not MHC restricted. NK cells also recognize and become activated by the Fc portions of those antibodies that are bound to cell surface epitopes. Once activated, NK cells release perforins and fragmentins to kill these decorated cells by a procedure known as **antibody-dependent cell-mediated cytotoxicity** (**ADCC**). Perforins assemble as pores within the plasmalemma of

target cells, whereas fragmentins drive the target cell into apoptosis. NK cells also possess integral proteins known as **killer activating receptors** that have an affinity to specific proteins on the cell membranes of nucleated cells. To protect self cells from this response, NK cells also possess additional transmembrane proteins, known as **killer inhibitor receptors**, that avoid the killing of healthy cells by recognizing MHC I molecules on the cell surface of these cells.

4. Antigen-Presenting Cells, Macrophages, and B cells

Antigen-presenting cells (**APCs**), macrophages, and B lymphocytes possess class II major histocompatibility complex molecules **(MHC II molecules)**, whereas all other nucleated cells possess **MHC I molecules**.

An APC phagocytoses and degrades the antigen into **epitopes**, small highly antigenic peptides 7 to 11 amino acids long. Each epitope is attached to a class II MHC molecule, and this complex is placed on the external aspect of its cell membrane. The MHC II-epitope complex is recognized by the T-cell receptor **(TCR)** in conjunction with the **CD4 molecule** of the T_H1 or T_H2 cells. Since the epitope must be complexed with a class II MHC molecule for the T cell to recognize it, the process is known as **MHC II restriction.**

Antigen-presenting cells and, specifically, **macrophages** produce and release a variety of cytokines that modulate the immune response. These include **interleukin-1,** which stimulates T helper cells and self-activated macrophages as well as **prostaglandin E_2** that attenuates some immune responses. Cytokines, such as **interferon**-γ released by other lymphoid cells, as well as by macrophages, enhance the phagocytic and cytolytic avidity of macrophages.

CLINICAL CONSIDERATIONS

Hodgkin's Disease

Hodgkin's disease is a neoplastic transformation of lymphocytes that is prevalent mostly in young males. Its clinical signs are asymptomatic initially because the swelling of the liver, spleen, and lymph nodes are not accompanied by pain. Other manifestations include the loss of weight, elevated temperature, diminished appetite, and generalized weakness. Histopathologic characteristics include the presence of Reed-Sternberg cells, easily recognizable by their large size, and the presence of two large, pale, oval nuclei in each cell.

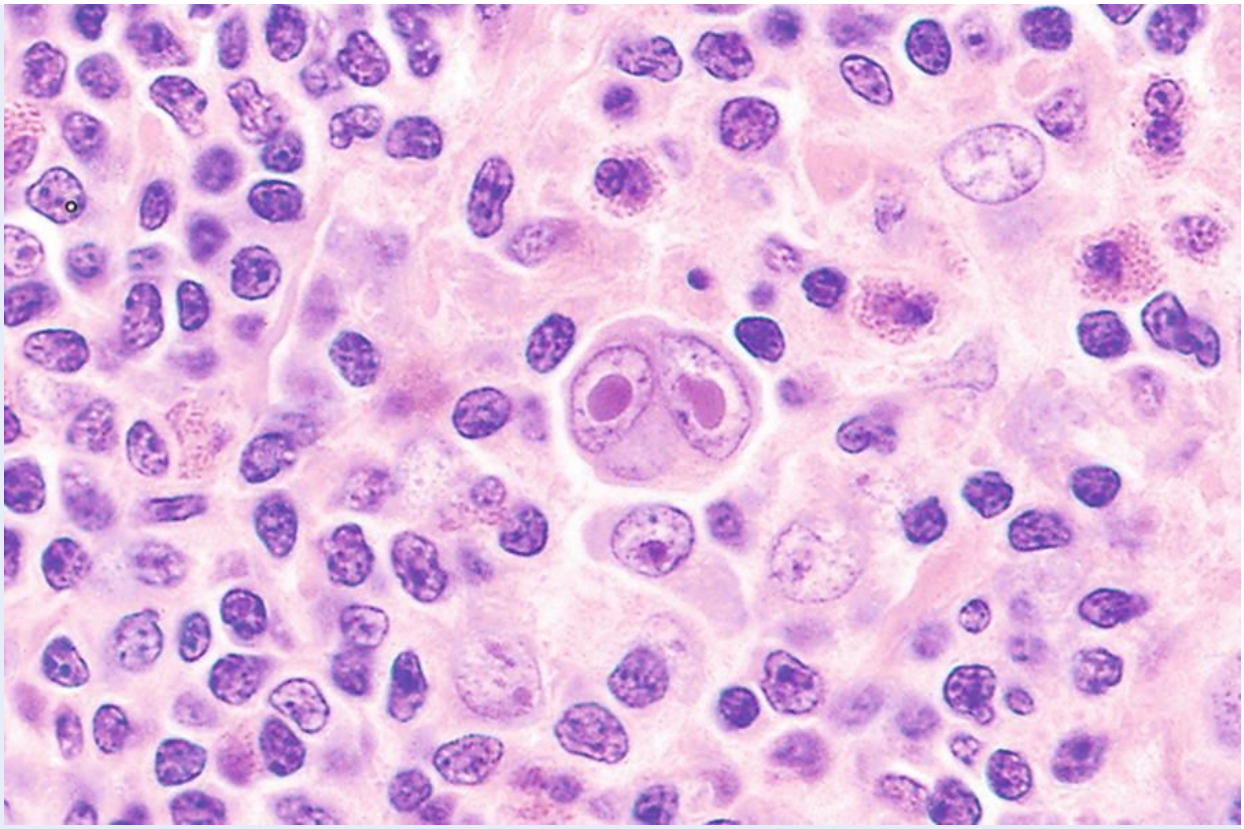

This photomicrograph is from the lymph node of a patient with Hodgkin's lymphoma displaying the characteristic binucleate Reed-Sternberg cell in the center of the field. Note the distinguishing eosinophilic nuclei that resemble nuclear inclusions. (Reprinted from Mills SE, et al., eds. Sternberg's Diagnostic Surgical Pathology, 6th ed. Philadelphia, PA: Lippincott Williams & Wilkins, 2015. p. 770, with permission.)

Wiskott-Aldrich Syndrome

Wiskott-Aldrich syndrome is an immunodeficiency disorder occurring only in boys and is characterized by eczema (dermatitis), lowered platelet count, and lymphocytopenia (abnormally low levels of lymphocytes, both B- and T-cell populations). The immunosuppressed state of these children leads to recurring bacterial infections, hemorrhage, and death at an early age. Most children who survive the first decade of life are stricken with leukemia or lymphoma.

DiGeorge's Syndrome

DiGeorge's syndrome is the name of the congenital disorder when the thymus fails to develop and the patient is unable to produce T lymphocytes. These patients cannot mount a cellularly mediated immune response, and some of

their humorally mediated responses are also disabled or curtailed. Most individuals with this syndrome die in early childhood as a result of uncontrollable infections.

Lymph Nodes During Infection

In a healthy patient with a normal amount of adipose tissue, the lymph nodes are small, soft structures that cannot be palpated easily. However, during an infection, the regional lymph nodes become enlarged and hard to the touch due to the large number of lymphocytes that are being formed within the node.

Burkitt Lymphoma

Burkitt lymphoma is very rapidly growing non-Hodgkin's lymphoma that has its origins in B cells. It is relatively rare in the United States but is more common in Central Africa, where it affects young males infected with the Epstein-Barr virus. It is also prevalent in people afflicted with the HIV. The lymphoma cells proliferate quickly and spread to lymph nodes and the small intestine. In more severe cases, the lymphoma cells can invade the central nervous system, bone marrow, and blood. If untreated, the disease is fatal, but treatment, especially in the early stages of the disease, has a very good prognosis.

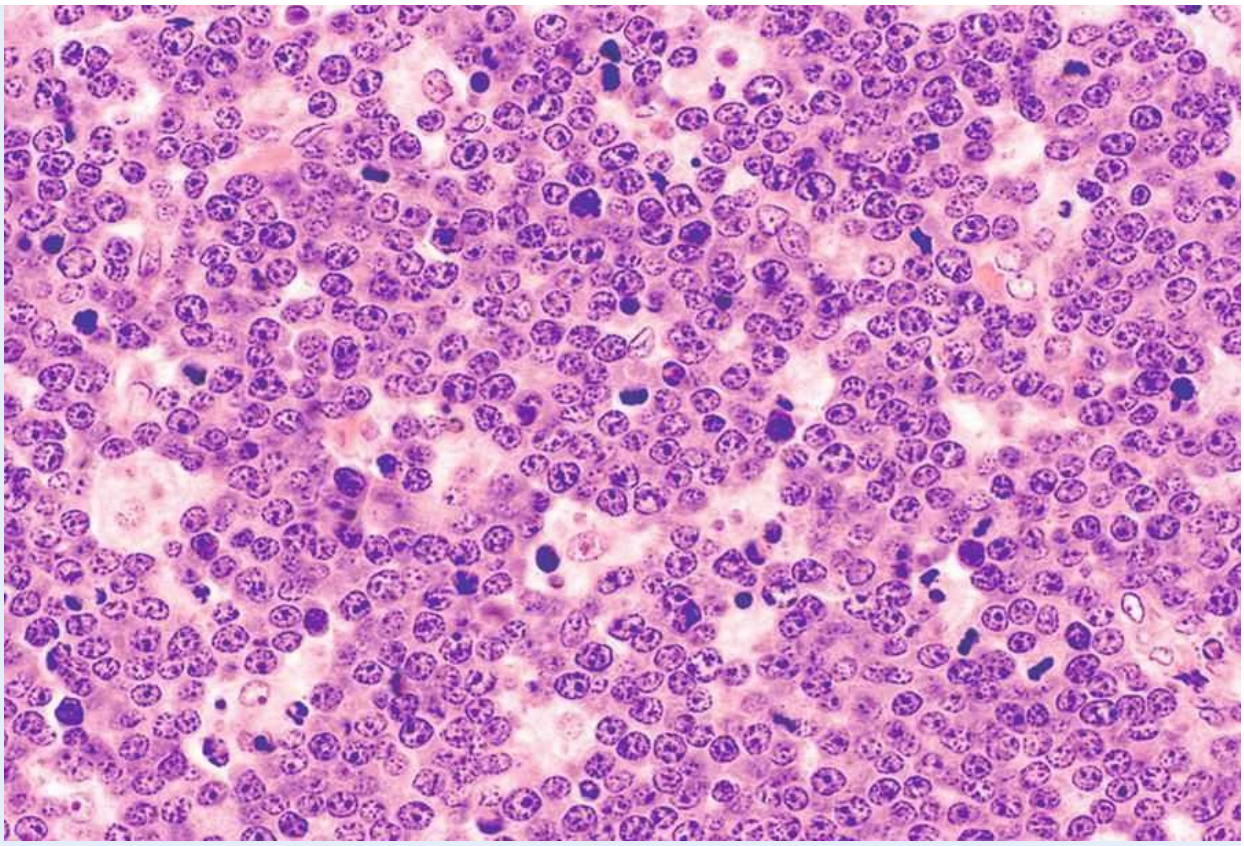

This photomicrograph is from a lymph node of a patient with Burkitt lymphoma. Note the presence of several mitotic figures in the field. The image resembles a “starry sky” due to the presence of an abundance of tingible body macrophages. (Reprinted from Mills SE, et al., eds. Sternberg's Diagnostic Surgical Pathology, 6th ed. Philadelphia: Lippincott Williams & Wilkins, 2015. p. 789, with permission.)

Peripheral T-Cell Lymphoma in the Spleen

A relatively rare disease, peripheral T-cell lymphomas in the spleen are derived from T cells and T-cell precursors that proliferate and invade various organs, including the skin and the spleen. When the spleen is affected, the cells are large and aggressive with clear cytoplasms. They congregate in the vicinity of the periarterial lymphatic sheaths (PALS). The prognosis of patients with peripheral T-cell lymphomas depends on whether or not the invading cells express the protein anaplastic lymphoma kinase (ALK). Patients whose cells express ALK respond to treatment much better than patients whose cells do not express this protein.

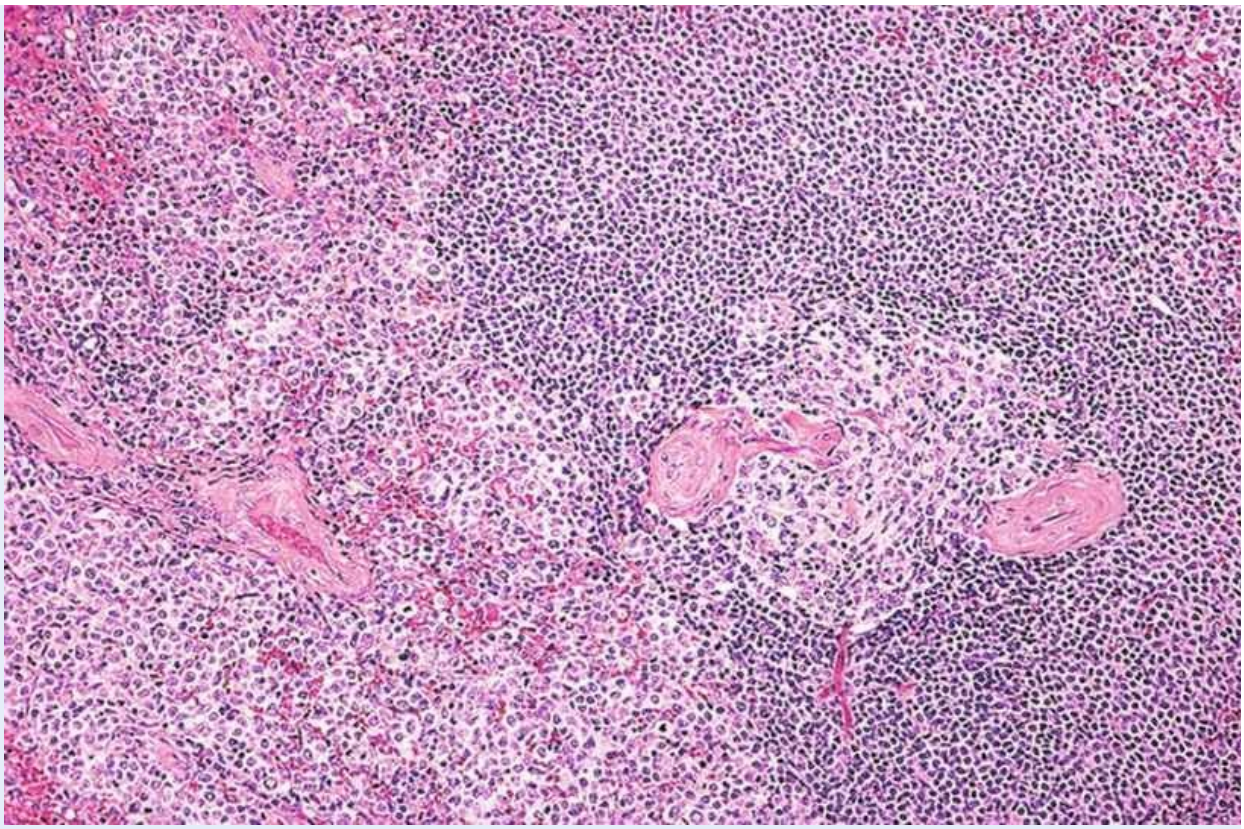

This photomicrograph is of the spleen of a patient with peripheral T-cell lymphoma. The large, clear cells surround the PALS and the B cell–rich germinal center appears unaffected. (Reprinted from Mills SE, et al., eds. Sternberg's Diagnostic Surgical Pathology, 6th ed. Philadelphia: Lippincott Williams & Wilkins, 2015. p. 830, with permission.)

GRAPHIC 9-1 Lymphoid Tissue

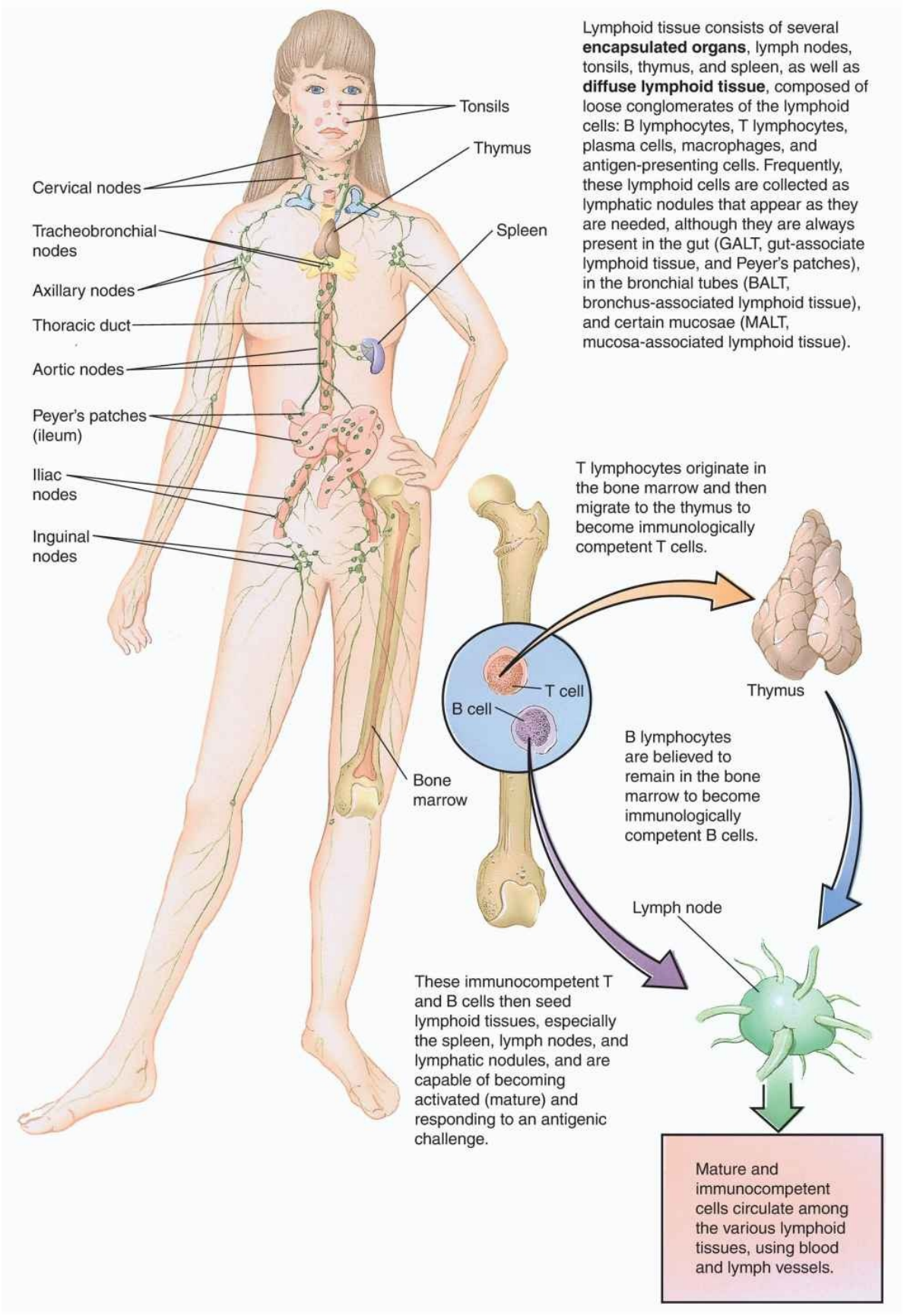

Lymphoid tissue consists of several **encapsulated organs**, lymph nodes, tonsils, thymus, and spleen, as well as **diffuse lymphoid tissue**, composed of loose conglomerates of the lymphoid cells: B lymphocytes, T lymphocytes, plasma cells, macrophages, and antigen-presenting cells. Frequently, these lymphoid cells are collected as lymphatic nodules that appear as they are needed, although they are always present in the gut (GALT, gut-associate lymphoid tissue, and Peyer's patches), in the bronchial tubes (BALT, bronchus-associated lymphoid tissue), and certain mucosae (MALT, mucosa-associated lymphoid tissue).

T lymphocytes originate in the bone marrow and then migrate to the thymus to become immunologically competent T cells.

B lymphocytes are believed to remain in the bone marrow to become immunologically competent B cells.

These immunocompetent T and B cells then seed lymphoid tissues, especially the spleen, lymph nodes, and lymphatic nodules, and are capable of becoming activated (mature) and responding to an antigenic challenge.

Mature and immunocompetent cells circulate among the various lymphoid tissues, using blood and lymph vessels.

GRAPHIC 9-2 Lymph Node, Thymus, and Spleen

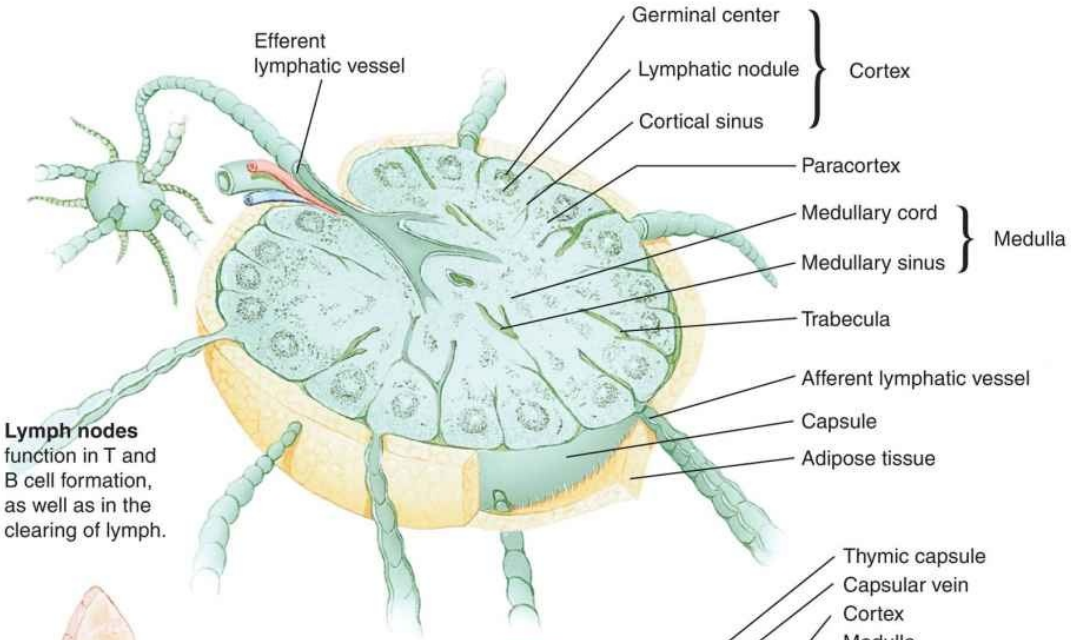

Lymph nodes function in T and B cell formation, as well as in the clearing of lymph.

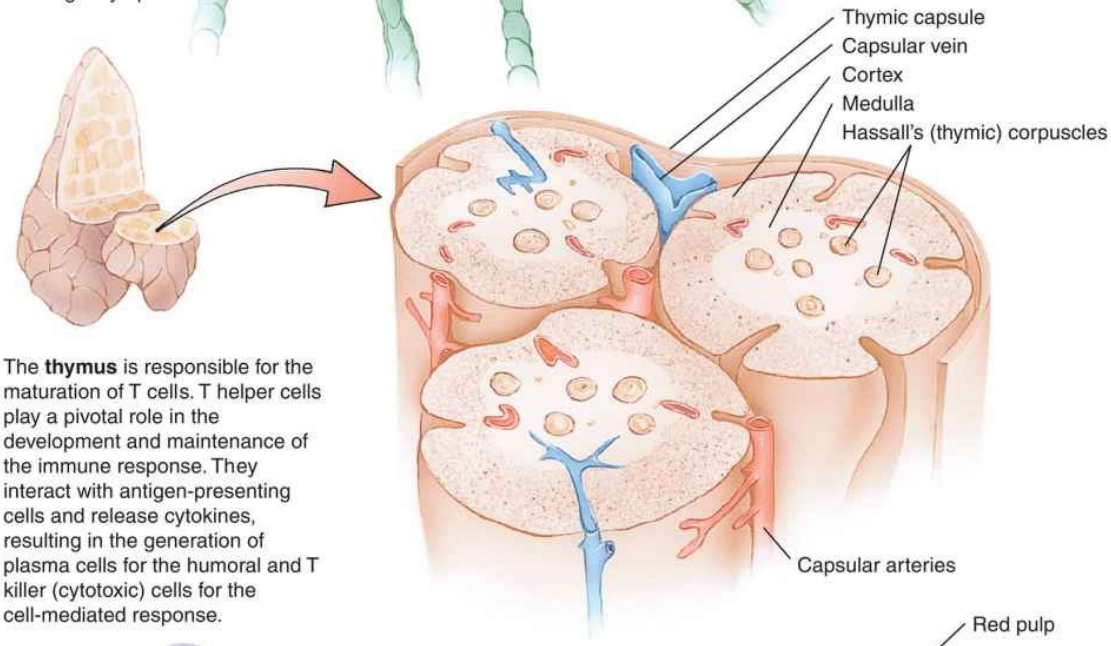

The **thymus** is responsible for the maturation of T cells. T helper cells play a pivotal role in the development and maintenance of the immune response. They interact with antigen-presenting cells and release cytokines, resulting in the generation of plasma cells for the humoral and T killer (cytotoxic) cells for the cell-mediated response.

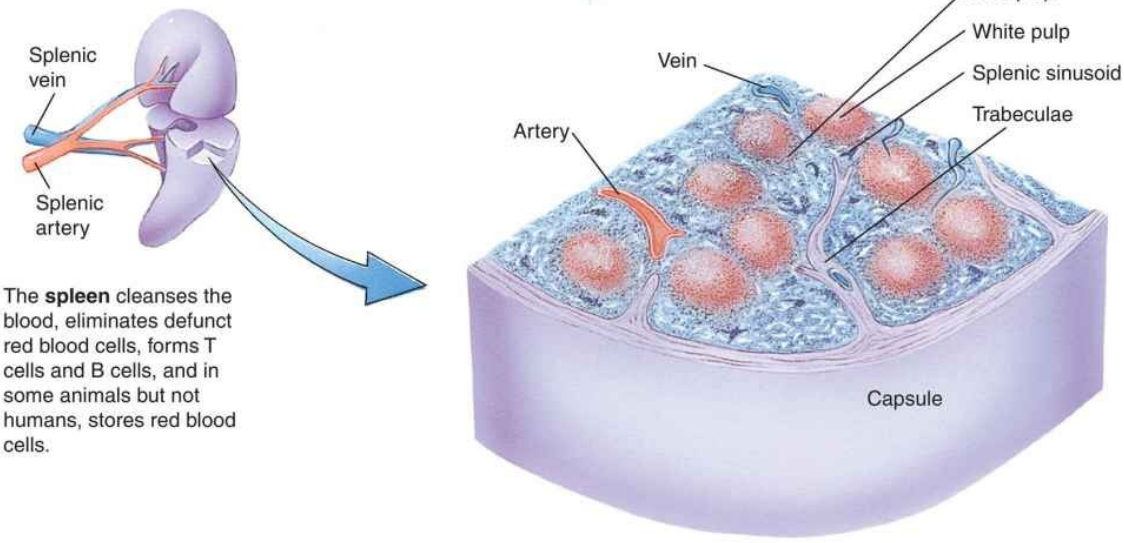

The **spleen** cleanses the blood, eliminates defunct red blood cells, forms T cells and B cells, and in some animals but not humans, stores red blood cells.

GRAPHIC 9-3 B Memory and Plasma Cell Formation

Antigen-dependent cross-linking of the surface antibodies activates the B cell which places the epitope-MHC II complex on the external aspect of its plasmalemma.

The TCR and CD4 molecules of the T_H2 cell recognize the B cell's MHC II-epitope complex. Additionally, binding of the B cell's CD40 molecule to the T_H2 cell's CD40 receptor induces the B cell to proliferate and the T_H2 cell to release of IL4, IL5, and IL6.

IL4, IL5, and IL6 induce the activation of B cells and their differentiation into B memory and plasma cells.

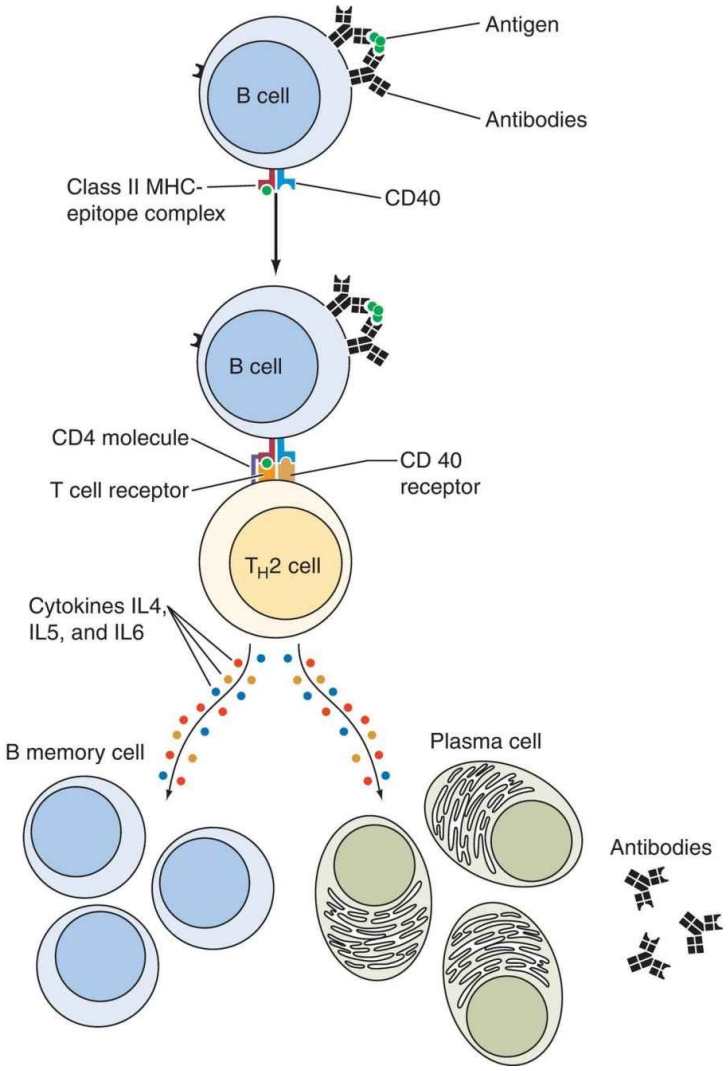

GRAPHIC 9-4 Cytotoxic T-Cell Activation and Killing of Virally Transformed Cells

The T cell receptor (TCR) and CD4 molecule of the T_H1 cell binds to the epitope and the MHC II of the antigen-presenting cell (APC), respectively. The binding induces the APC to express B7 molecules on its plasmalemma, which then binds to the CD28 molecule of the T_H1 cell, inducing that cell to release IL2.

The same APC expresses the MHC I-epitope complex, which is recognized by the CD8 molecule and the TCR of the cytotoxic T lymphocyte (CTL). Additionally, the CD28 molecule of the CTL binds with the B7 molecule on the APC plasmalemma. These interactions induce the expression of IL2 receptors on the CTL plasma membrane. Binding of IL2 (released by the T_H1 cell) to the IL2 receptors of the CTL induces that cell to proliferate.

The plasmalemma of virally transformed cells expresses MHC I-epitope complex, which is recognized by the CD8 molecule and TCR of the newly formed cytotoxic T lymphocytes. The binding of the CTL induces these cells to secrete perforins and fragmentins. The former assemble to form pores in the plasma membrane of the transformed cell, and frammentin drives the transformed cell into apoptosis.

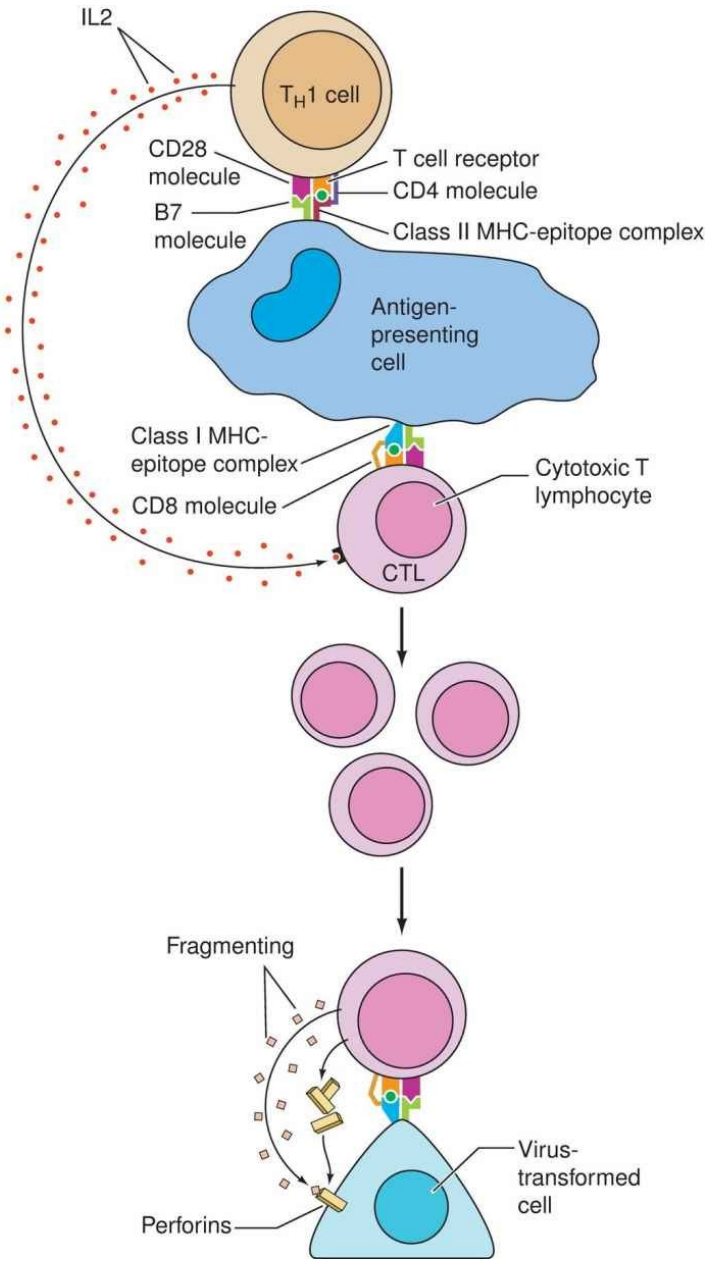

GRAPHIC 9-5 Macrophage Activation by T_H1 Cells

Bacteria-infected macrophages bear MHC II-epitope complexes on their plasmalemma that, if recognized by the CD4 molecule and TCR of T_H1 cells, activates these T cells, causing them to release IL2 and to express IL2 receptors on their plasma membrane. Binding of IL2 to the IL2 receptors induces proliferation of the T_H1 cells.

The TCR and CD4 molecules of the newly formed T_H1 cells recognize and bind to the MHC II-epitope complexes of bacteria-infected macrophages. The binding causes activation of these T_H1 cells so that they release γ-interferon, a cytokine that encourages the macrophages to destroy their endocytosed bacteria.

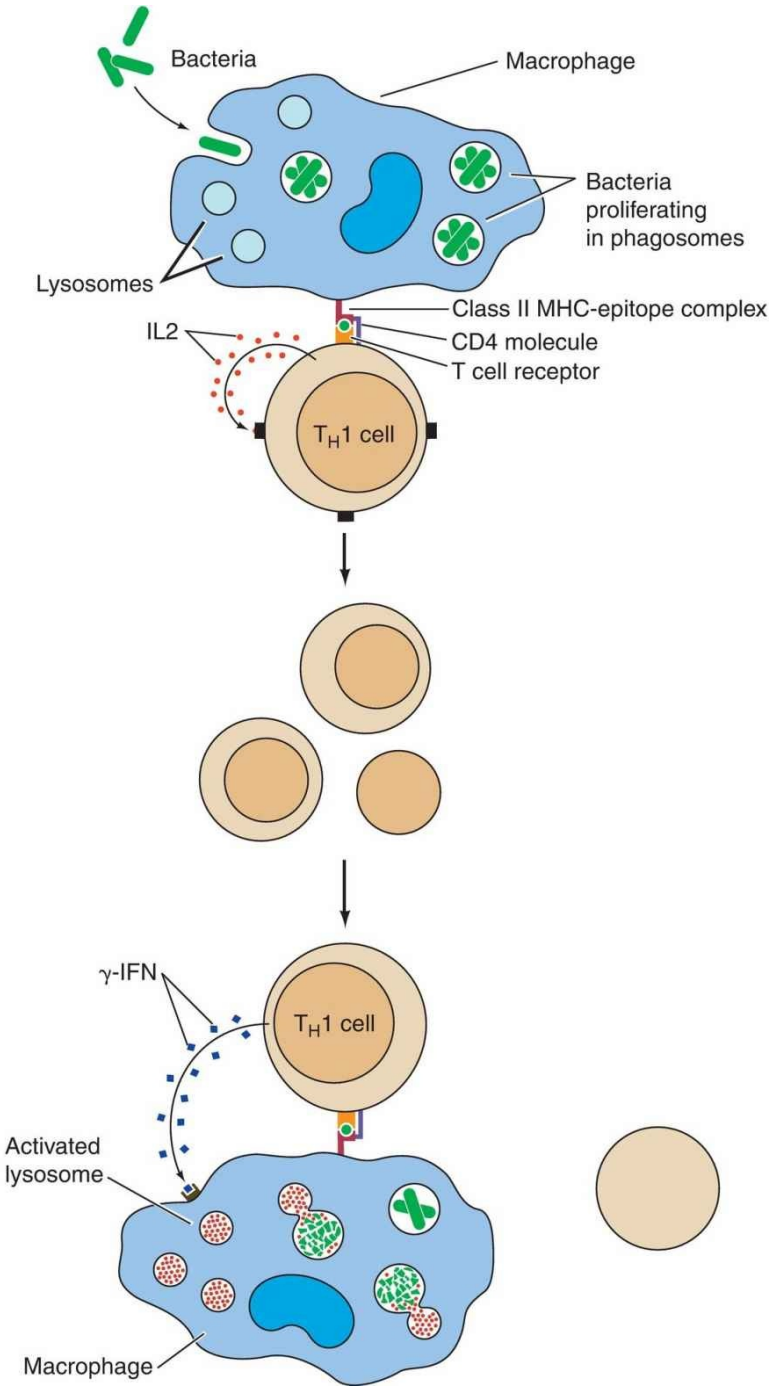

PLATE 9-1 Lymphatic Infiltration, Lymphatic Nodule

FIGURE 1 Lymphatic infiltration. Monkey duodenum. Plastic section. ×540.

The **connective tissue** (CT) deep to moist epithelia is usually infiltrated by loosely aggregated **lymphocytes** (Ly) and **plasma cells** (PC), evident from their clockface nuclei. Observe that the simple columnar **epithelium** (E) contains not only the **nuclei** (N) of epithelial cells but also dark, dense nuclei of lymphocytes (*arrows*), some of which are in the process of migrating from the lamina propria (connective tissue) into the lumen of the duodenum. Note also the presence of a **lacteal** (La), a blindly ending, lymph-filled lymphatic channel unique to the small intestine. These vessels can be recognized by the absence of red blood cells, although nucleated white blood cells may frequently occupy their lumen.

FIGURE 2 Lymphatic nodule. Monkey. Plastic section. ×132.

The gut-associated lymphatic nodule in this photomicrograph is part of a cluster of nodules known as **Peyer's patches** (PP) and is taken from the monkey ileum. The **lumen** (L) of the small intestine is lined by a simple columnar **epithelium** (E) with numerous **goblet cells** (GC). However, note that the epithelium is modified over the lymphoid tissue into a **follicle-associated epithelium** (FAE), whose cells are shorter, infiltrated by lymphocytes, and display no goblet cells. Observe that this particular lymphatic nodule presents no germinal center but is composed of several cell types, as recognized by nuclei of various sizes and densities. These will be described in Figures 3 and 4. Although this lymphatic nodule is unencapsulated, the **connective tissue** (CT) between the **smooth muscle** (SM) and the lymphatic nodule is free of infiltrate.

FIGURE 3 Lymphatic nodule (Secondary nodule). Monkey. Plastic section. ×270.

This is a higher magnification of a lymphatic nodule from Peyer's patches in the monkey ileum. Note that the lighter staining **germinal center** (Gc) is surrounded by the **corona** (Co) of darker staining cells possessing only a limited amount of cytoplasm around a dense nucleus. These cells are small **lymphocytes** (Ly). Germinal centers form in response to an antigenic challenge and are composed of lymphoblasts and plasmablasts, whose nuclei stain much lighter than those of small lymphocytes. The *boxed area* is presented at a higher magnification in the following figure.

FIGURE 4 Lymphatic nodule (Secondary nodule). Monkey. Plastic section. ×540.

This is a higher magnification of the *boxed area* of the previous figure. Observe the **small lymphocytes** (Ly) at the periphery of the **germinal center** (Gc). The activity of this center is evidenced by the presence of mitotic figures (*arrow*) as well as the **lymphoblasts** (LB) and **plasmablasts** (PB). The germinal center is the site of production of small lymphocytes that then migrate to the periphery of the lymphatic nodule to form the corona.

KEY

Co	corona	**GC**	goblet cell	**PB**	plasmablast
CT	connective tissue	**L**	lumen	**PC**	plasma cell
E	epithelium	**La**	lacteal	**PP**	Peyer's patch
FAE	follicle-associated epithelium	**LB**	lymphoblast	**SM**	smooth muscle
		Ly	small lymphocyte		
Gc	germinal center	**N**	nucleus		

E
CT
PC
PC
N
Ly
La
E

FIGURE 1

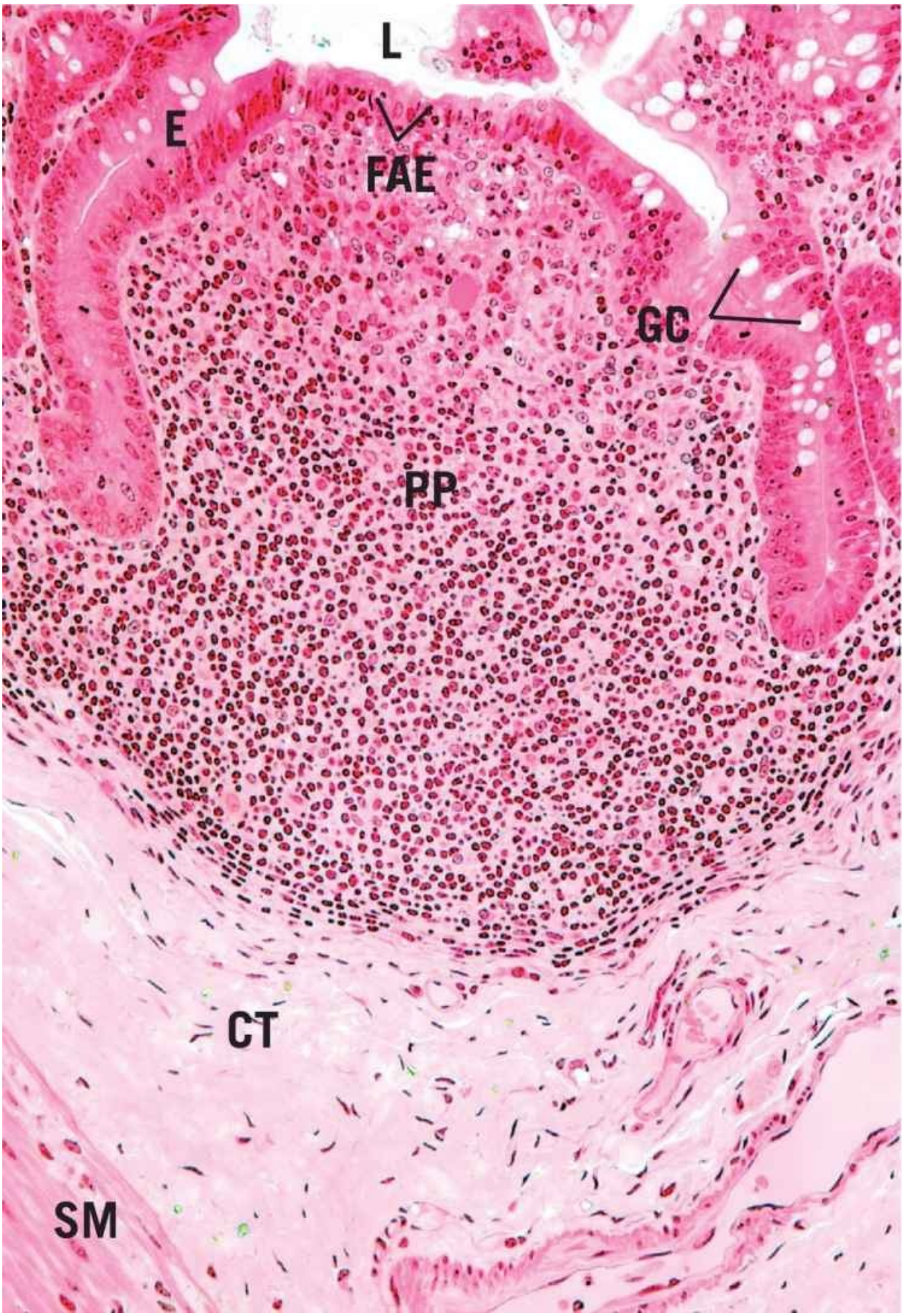
L
E
FAE
GC
PP
CT
SM

FIGURE 2

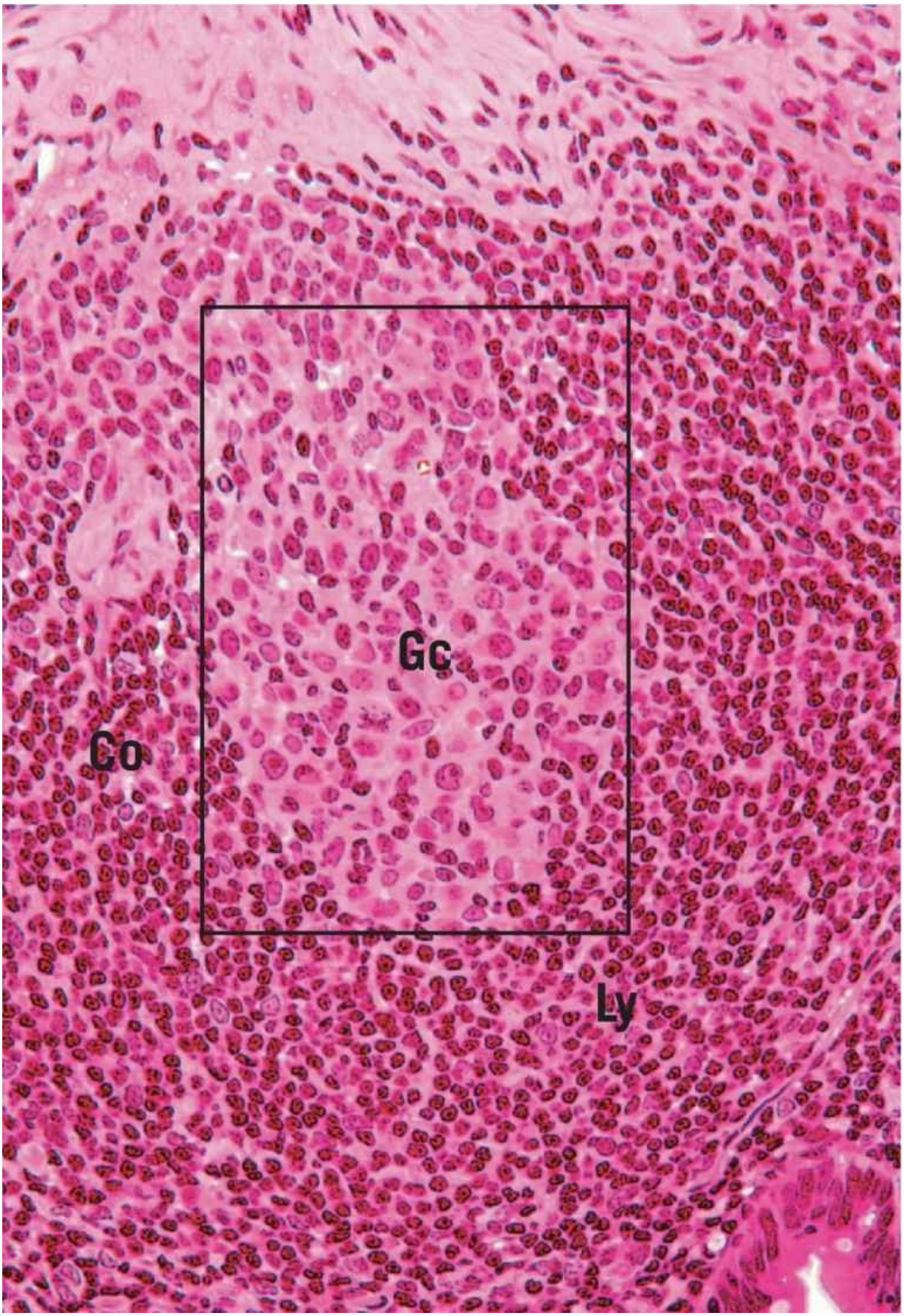
Gc
Co
Ly

FIGURE 3

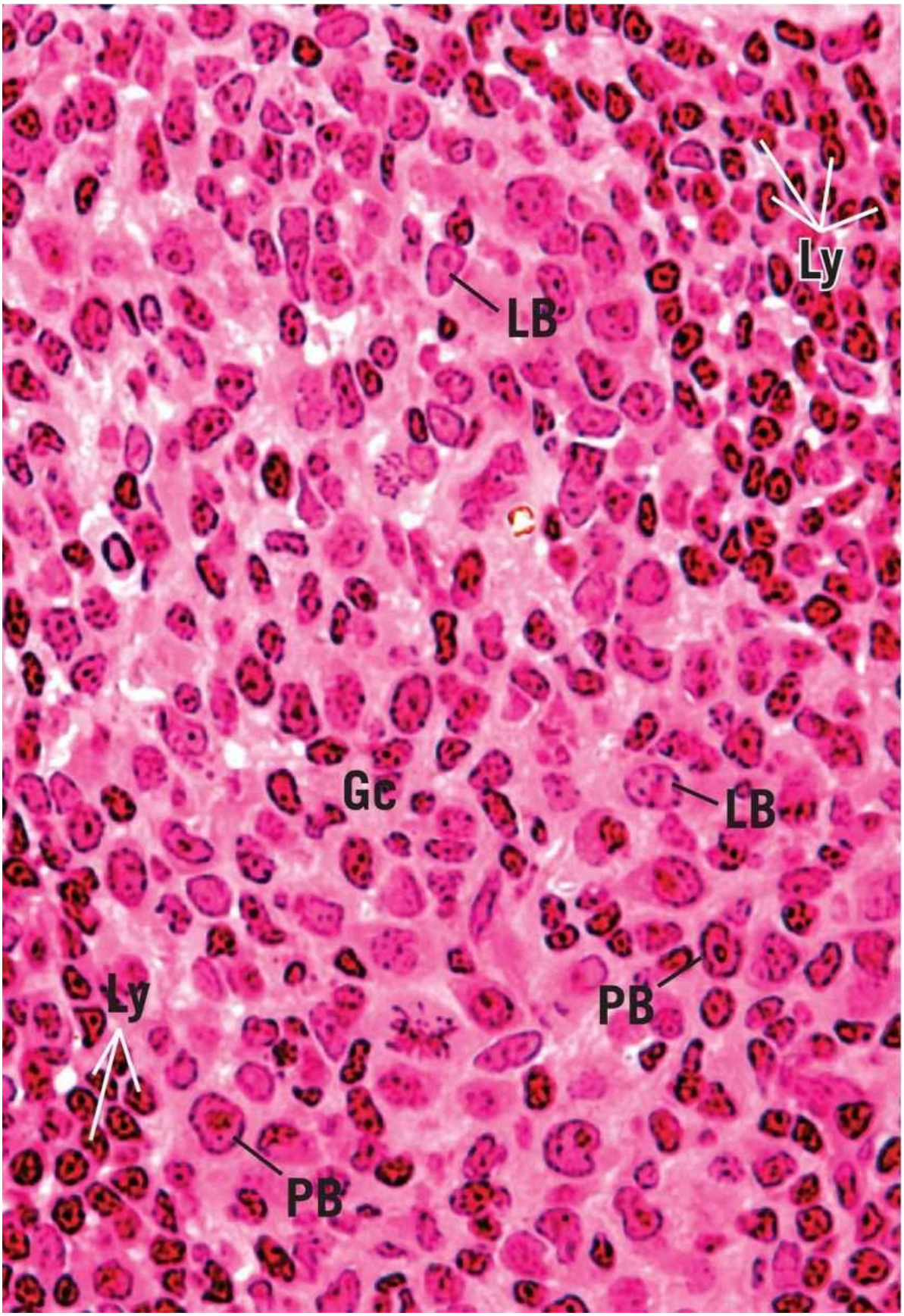
Ly
LB
Gc
LB
PB
Ly
PB

FIGURE 4

PLATE 9-2 Lymph Node

FIGURE 1 Lymph node. Paraffin section. ×14.

Lymph nodes are kidney-shaped structures possessing a convex and a concave (hilar) surface. They are invested by a connective tissue **capsule** (Ca) that sends **trabeculae** (T) into the substance of the node, thereby subdividing it into incomplete compartments. The compartmentalization is particularly prominent in the **cortex** (C), the peripheral aspect of the lymph node. The lighter staining central region is the **medulla** (M). The zone between the medulla and cortex is the **paracortex** (PC). Observe that the cortex displays numerous **lymphatic nodules** (LN), many with **germinal centers** (Gc). This is the region of B lymphocytes, whereas the paracortex is particularly rich in T lymphocytes. Note that the medulla is composed of **sinusoids** (S), **trabeculae** (T) of connective tissue conducting blood vessels, and **medullary cords** (MC). The medullary cords are composed of lymphocytes, macrophages, reticular cells, and plasma cells. Lymph enters the lymph node, and as it percolates through sinuses and sinusoids, foreign substances and non–self-antigenic elements are removed from it by phagocytic activity of macrophages.

FIGURE 2 Lymph node. Monkey. Plastic section. ×270.

Afferent lymphatic vessels (AV) enter the lymph node at its convex surface. These vessels bear **valves** (V) that regulate the direction of flow. Lymph enters the **subcapsular sinus** (SS), which contains numerous **macrophages** (Ma), **lymphocytes** (Ly), and antigen-transporting cells. These sinuses are lined by **endothelial cells** (EC), which also cover the fine collagen fibers that frequently span the sinus to create a turbulence in lymph flow. Lymph from the subcapsular sinus enters the cortical sinus and then moves into the medullary sinusoids. It is here that lymphocytes also migrate into the sinusoids, leaving the lymph node via the efferent lymph vessels eventually to enter the general circulation.

FIGURE 3 Lymph node. Monkey. Plastic section. ×132.

The cortex of the lymph node is composed of numerous lymphatic nodules, one of which is presented in this photomicrograph. Observe that the lymph node is usually surrounded by **adipose tissue** (AT). The thin connective tissue **capsule** (Ca) sends **trabeculae** (T) into the substance of the lymph node. Observe that the lymphatic nodule possesses a dark staining **corona** (Co), composed mainly of **small lymphocytes** (Ly) whose heterochromatic nuclei are responsible for their staining characteristics. The **germinal center** (Gc) displays numerous cells with lightly staining nuclei, belonging to dendritic reticular cells, plasmablasts, and lymphoblasts.

FIGURE 4 Lymph node. Human. Silver stain. Paraffin section. ×132.

The hilum of the human lymph node displays the collagenous connective tissue **capsule** (Ca), from which numerous **trabeculae** (T) enter into the substance of the lymph node. Observe that the region of the hilum is devoid of lymphatic nodules but is particularly rich in **medullary cords** (MC). Note that the basic framework of these medullary cords, as well as of the lymph node, is composed of thin reticular fibers (*arrows*), which are connected to the collagen fiber bundles of the trabeculae and capsule.

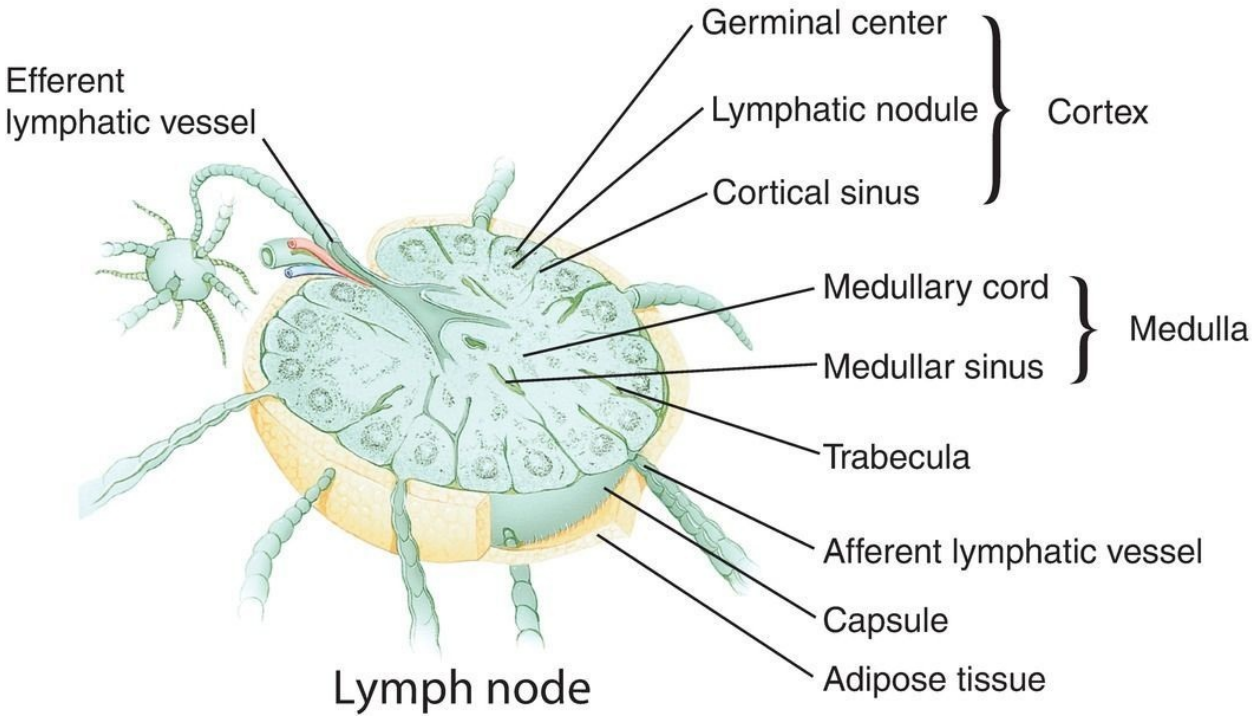

KEY

AT	adipose tissue	**EC**	endothelial cell	**MC**	medullary cord
AV	afferent lymphatic vessel	**Gc**	germinal center	**PC**	paracortex
		LN	lymphatic nodule	**S**	sinusoid
C	cortex	**Ly**	small lymphocyte	**SS**	subcapsular sinus
Ca	capsule	**M**	medulla	**T**	trabeculae
Co	corona	**Ma**	macrophage	**V**	valve

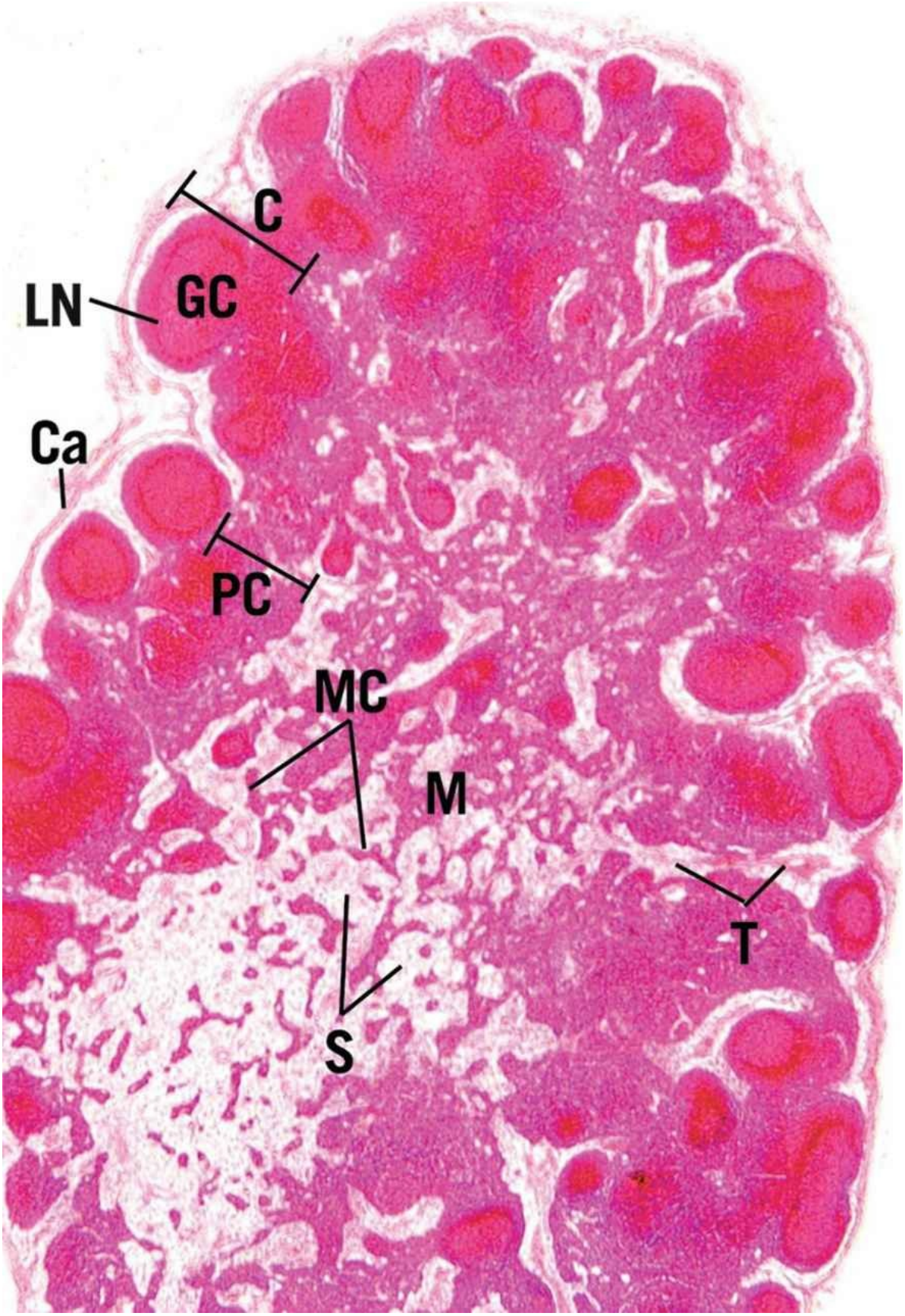
C
LN
GC
Ca
PC
MC
M
T
S

FIGURE 1

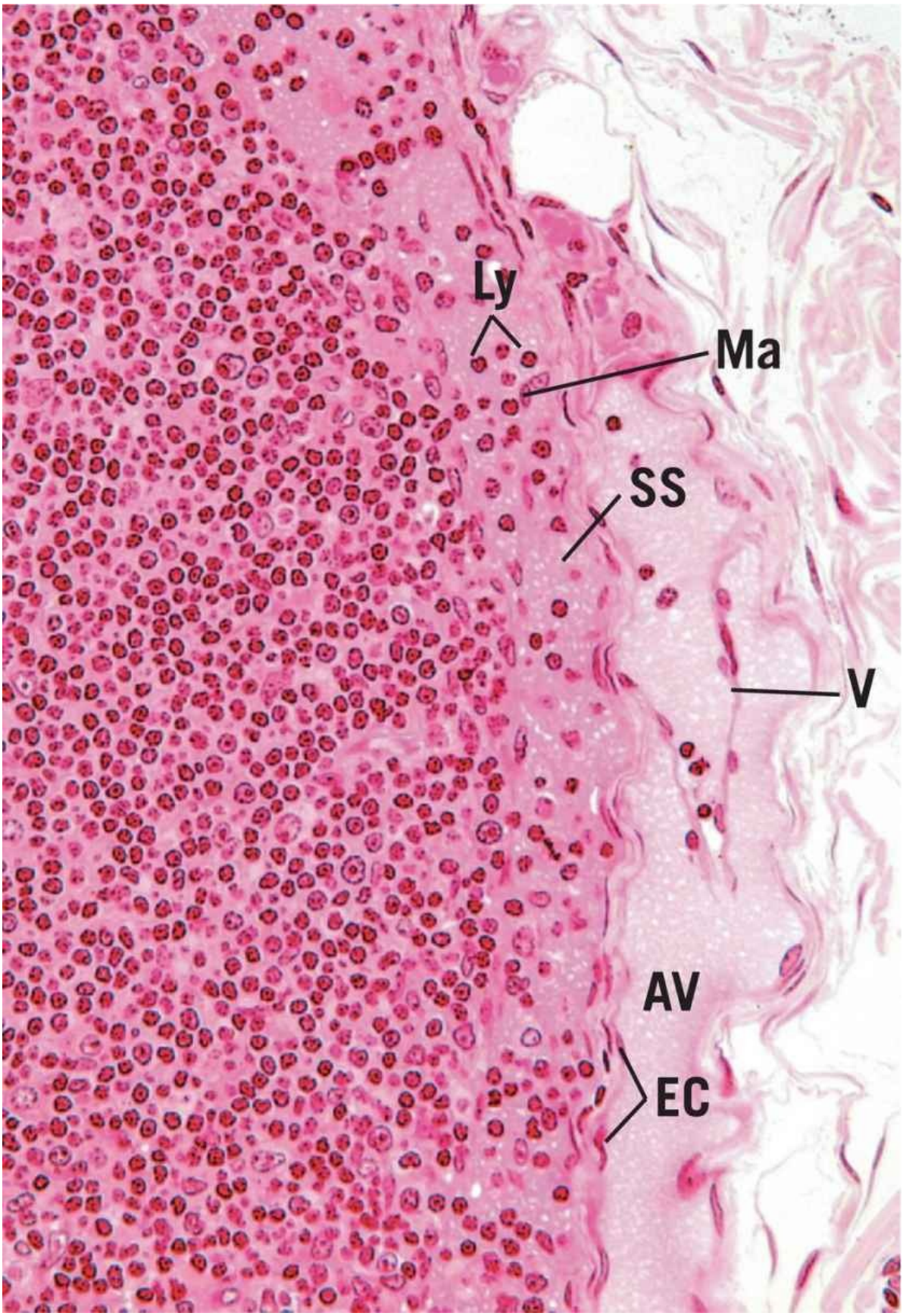
Ly
Ma
SS
V
AV
EC

FIGURE 2

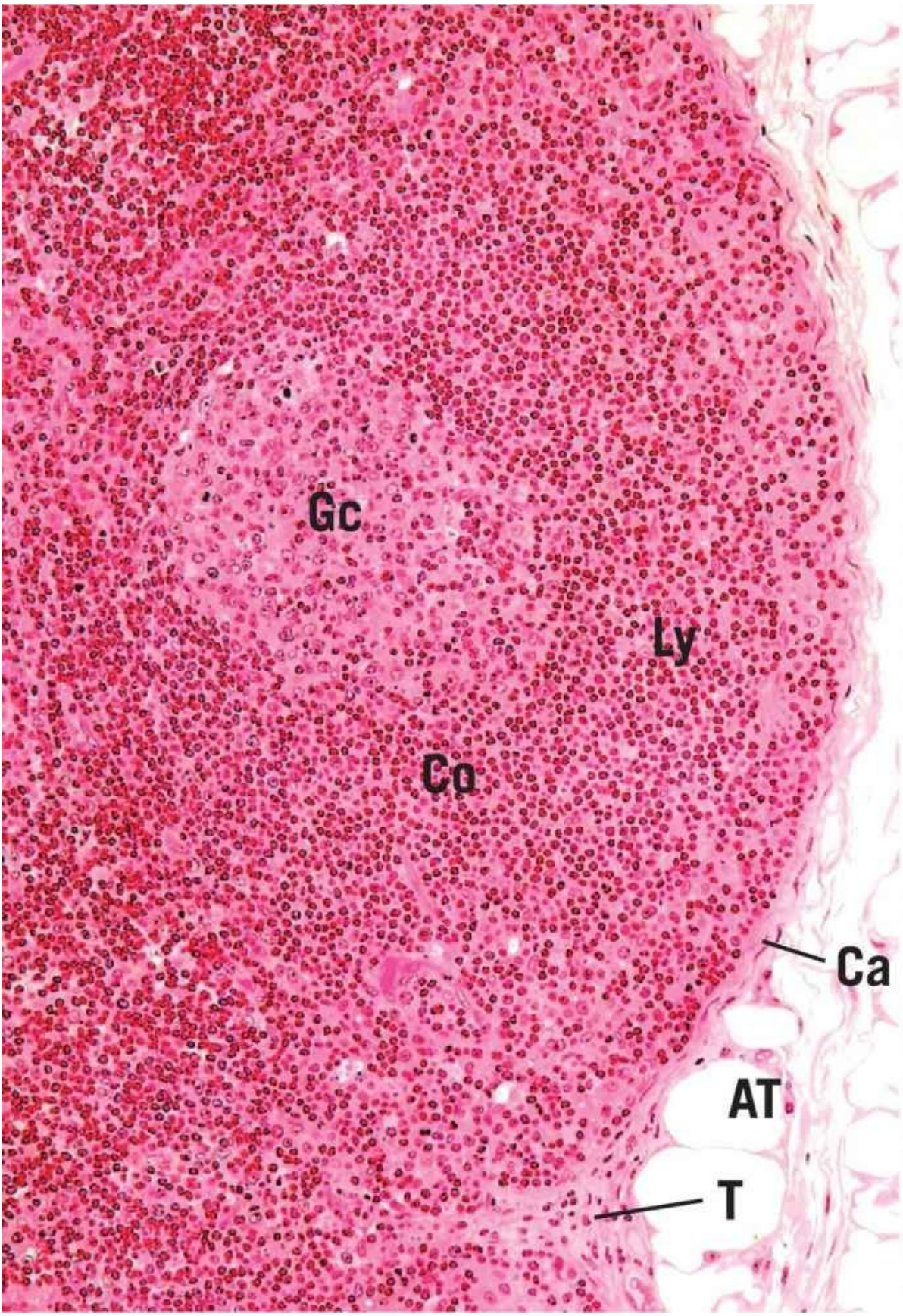
Gc
Ly
Co
Ca
AT
T

FIGURE 3

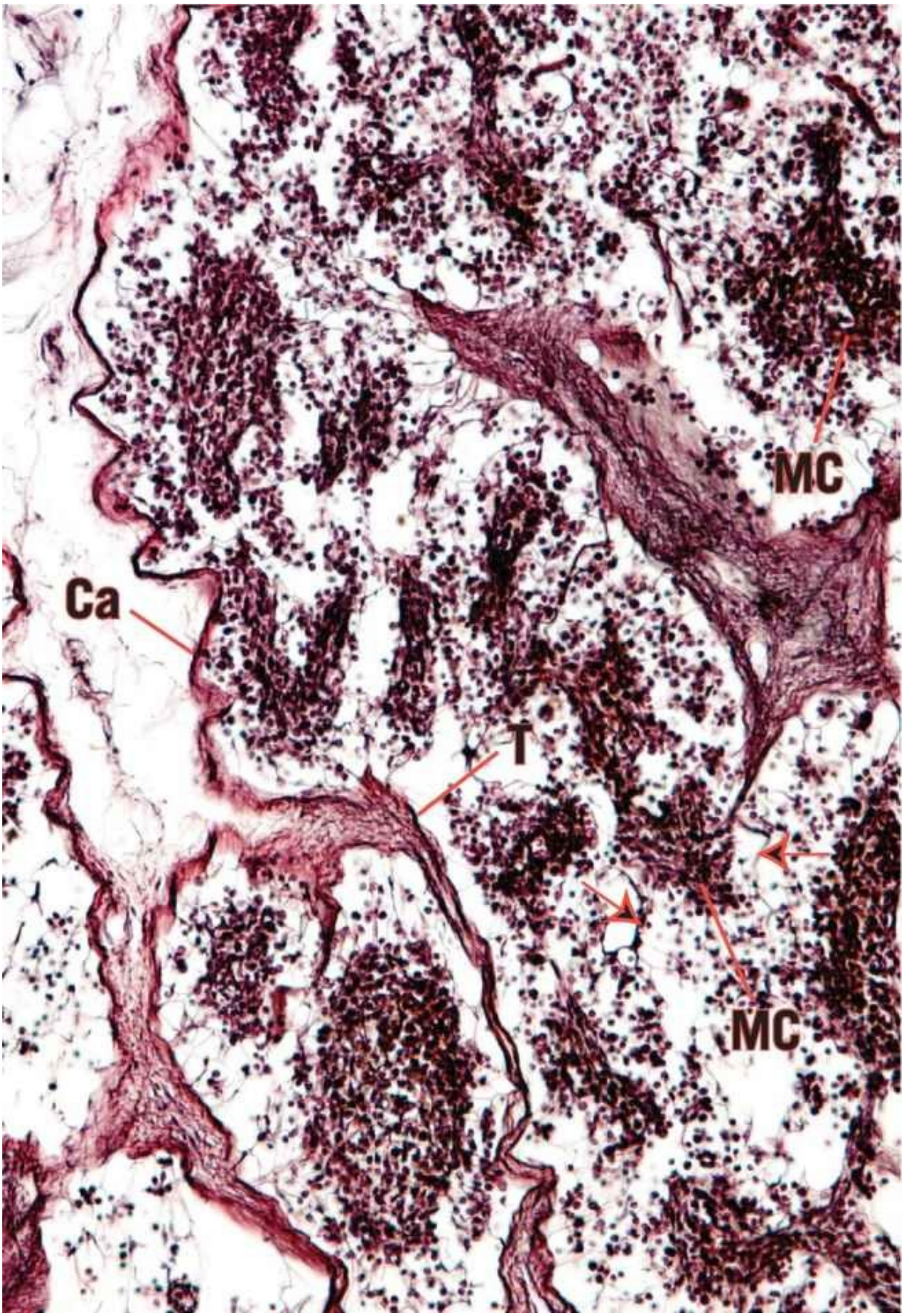
MC
Ca
T
MC

FIGURE 4

PLATE 9-3 Lymph Node, Tonsils

FIGURE 1 Lymph node. Paraffin section. ×132.

The medulla of the lymph node is rich in endothelially lined **sinusoids** (S), which receive lymph from the cortical sinuses. Surrounding the sinusoids are many **medullary cords** (MC), packed with macrophages, small lymphocytes, and plasma cells, whose nuclei (*arrows*) stain intensely. Both T and B lymphocytes populate the medullary cords, since they are in the process of migrating from the paracortex and cortex, respectively. Some of these lymphocytes will leave the lymph node using the sinusoids and efferent lymphatic vessels at the hilum. The medulla also displays connective tissue **trabeculae** (T), connective tissue elements that are conduits for **blood vessels** (BV), which enter and leave the lymph node at the hilum.

FIGURE 2 Lymph node. Monkey. Plastic section. ×540.

High magnification of a **sinusoid** (S) and surrounding **medullary cords** (MC) of a lymph node medulla. Note that the medullary cords are populated by macrophages, **plasma cells** (PC), and small **lymphocytes** (Ly). The sinusoids are lined by a discontinuous **endothelium** (EC). The lumen contains lymph, small **lymphocytes** (Ly), and **macrophages** (Ma). The vacuolated appearance of these macrophages is indicative of their active phagocytosis of particulate matter.

FIGURE 3 Palatine tonsil. Human. Paraffin section. ×14.

The palatine tonsil is an aggregate of **lymphatic nodules** (LN), many of which possess **germinal centers** (Gc). The palatine tonsil is covered by a stratified squamous nonkeratinized **epithelium** (E) that lines the deep **primary crypts** (PCr) that invaginate deeply into the substance of the tonsil. Frequently **secondary crypts** (SCr) are evident, also lined by the same type of epithelium.

The crypts frequently contain debris (*arrow*) that consists of decomposing food particles as well as lymphocytes that migrate from the lymphatic nodules through the epithelium to enter the crypts. The deep surface of the palatine tonsil is covered by a thickened connective tissue **capsule** (Ca).

FIGURE 4 Pharyngeal tonsil. Human. Paraffin section. ×132.

The pharyngeal tonsil, located in the nasopharynx, is a loose aggregate of lymphatic nodules, often displaying **germinal centers** (Gc). The **epithelial lining** (E) is pseudostratified ciliated columnar with occasional patches of stratified squamous nonkeratinized epithelium (*asterisk*). The lymphatic nodules are located in a loose, collagenous **connective tissue** (CT) that is infiltrated by small **lymphocytes** (Ly). Note that lymphocytes migrate through the epithelium (*arrows*) to gain access to the nasopharynx.

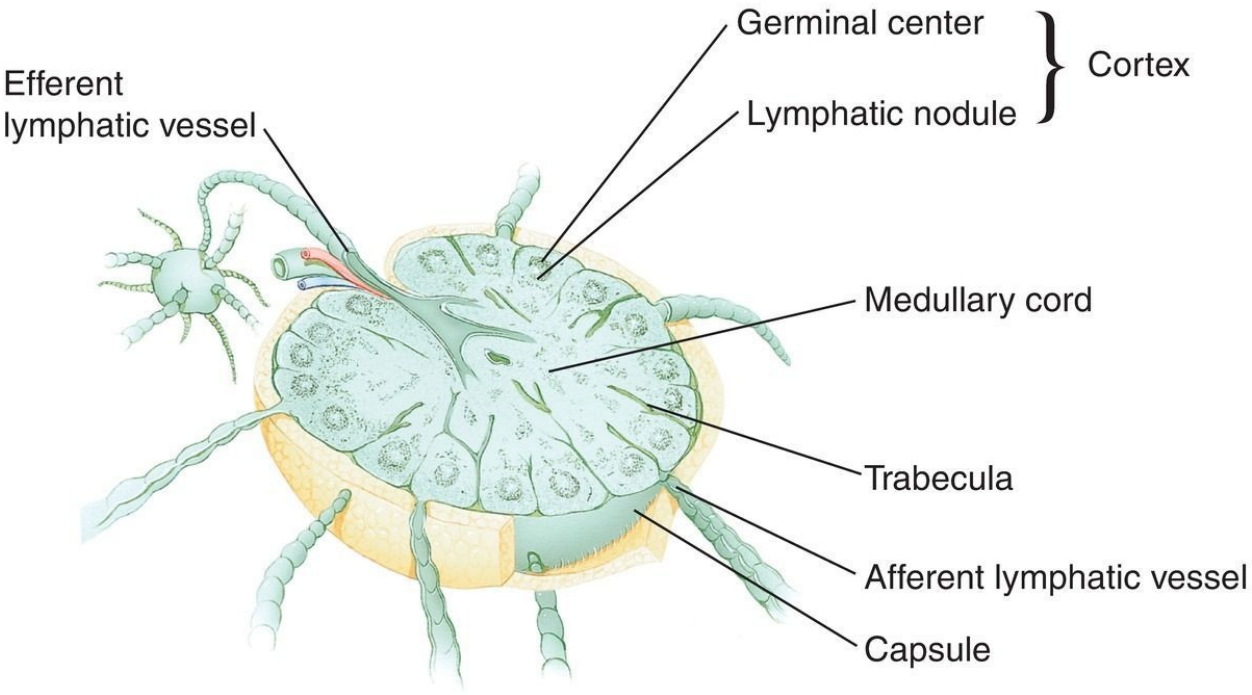

Lymph node

KEY

BV	blood vessel	**Gc**	germinal center	**PC**	plasma cell
Ca	capsule	**LN**	lymphatic nodule	**PCr**	primary crypt
CT	connective tissue	**Ly**	lymphocyte	**S**	sinusoid
E	epithelium	**Ma**	macrophage	**T**	trabeculae
EC	endothelial cell	**MC**	medullary cord	**SCr**	secondary crypt

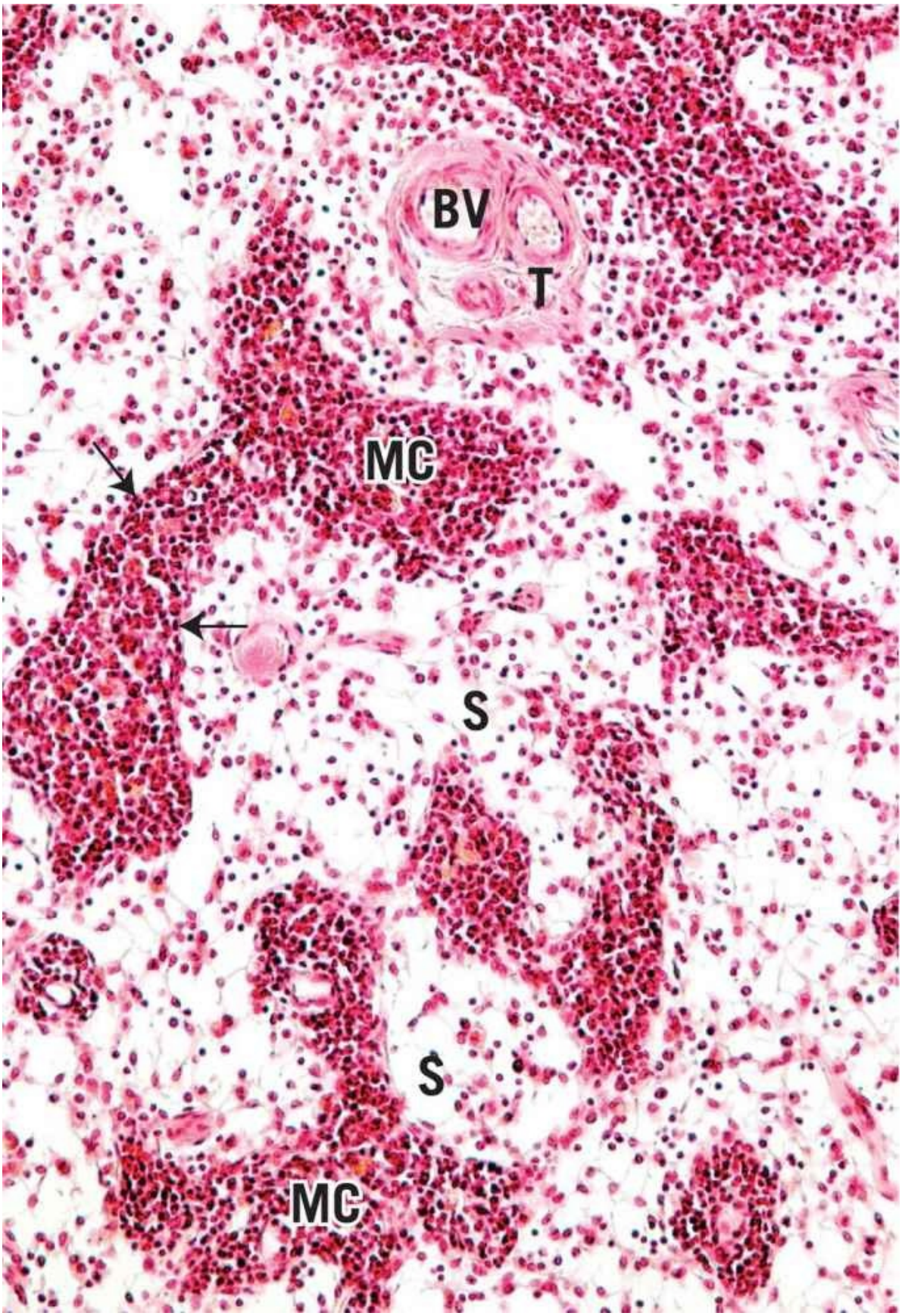
BV
T
MC
S
S
MC

FIGURE 1

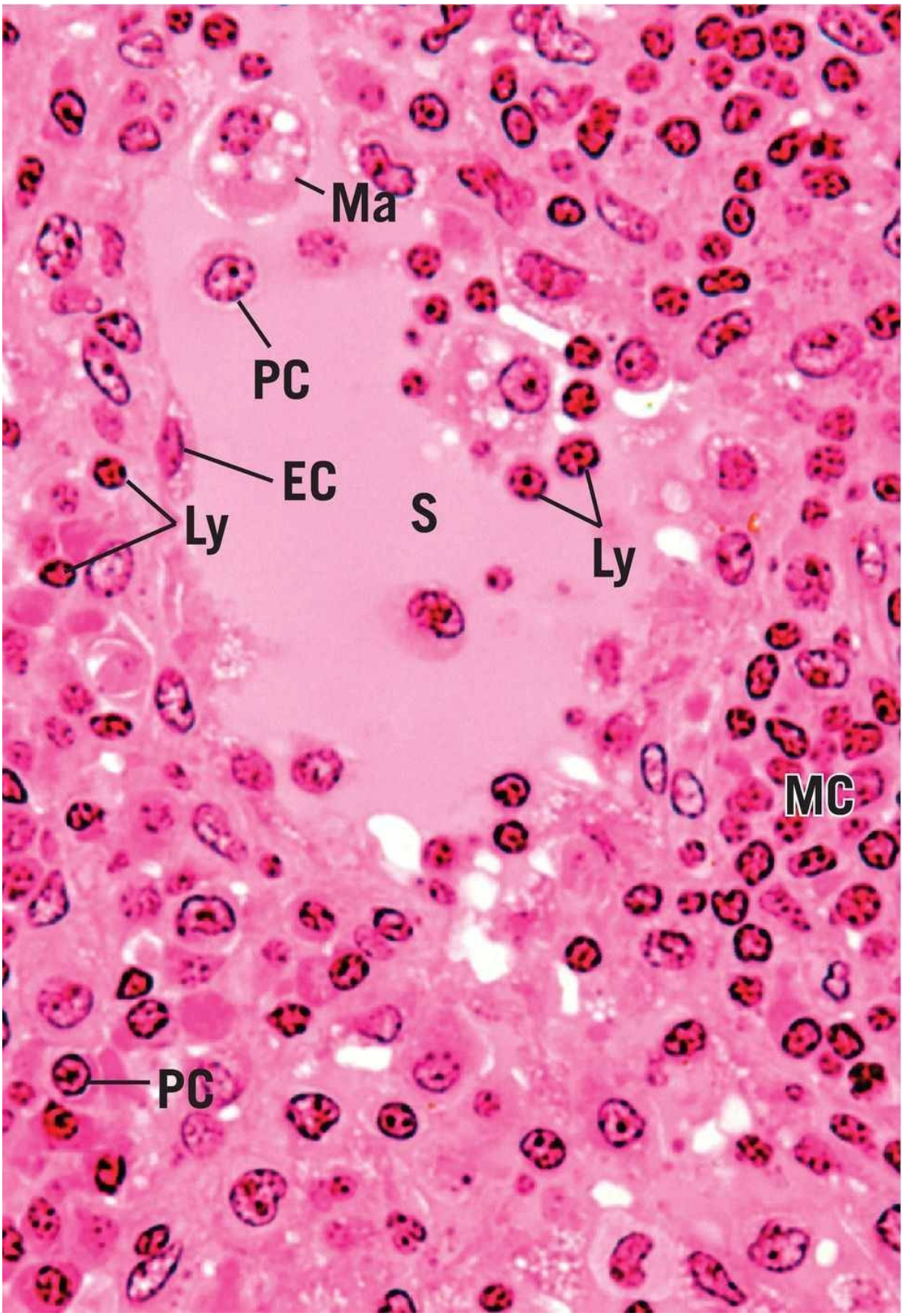
Ma
PC
EC
Ly
S
Ly
MC
PC

FIGURE 2

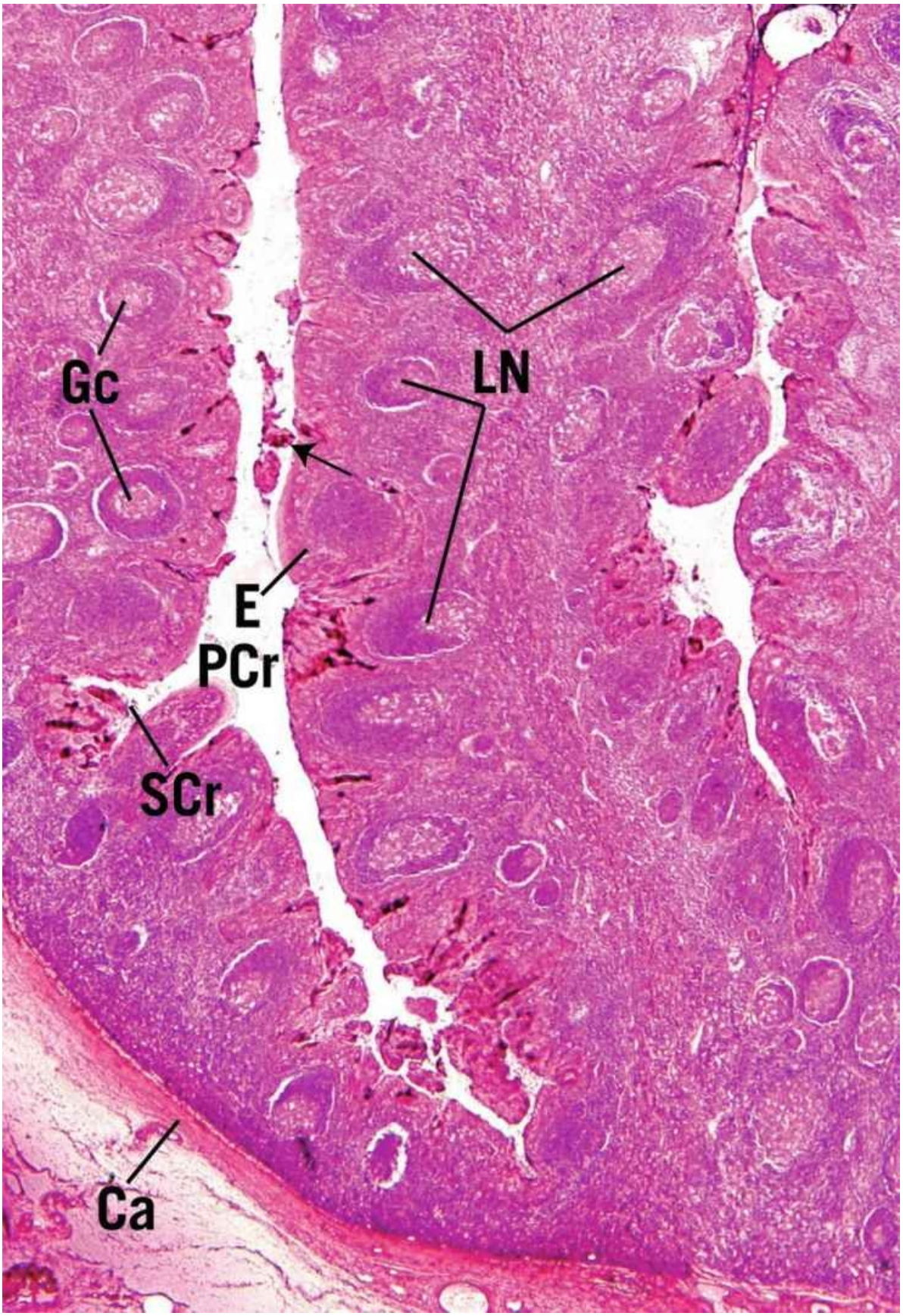
Gc
LN
E
PCr
SCr
Ca

FIGURE 3

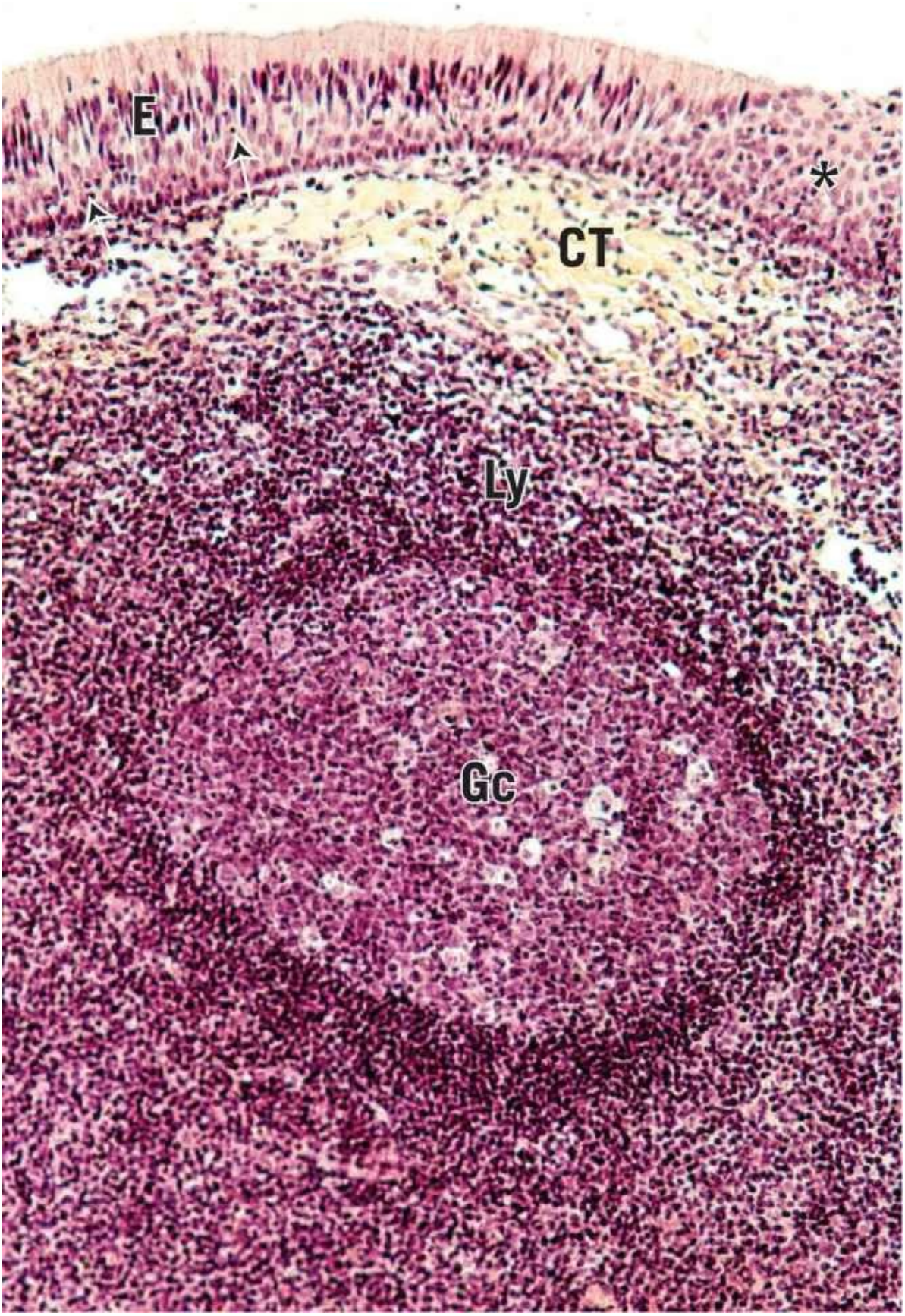
E
CT
Ly
Gc

FIGURE 4

PLATE 9-4 Lymph Node, Electron Microscopy

FIGURE 1 Popliteal lymph node. Mouse. Electron microscopy. ×8,608.

Electron micrograph of a mouse lymph node. Immediately deep to the **capsule** (Ca) lies the subcapsular sinus occupied by three **lymphocytes**, one of which is labeled (L), as well as the **process** (P) of an antigen-transporting (antigen-presenting) cell, whose cell body (*arrowheads*) and nucleus are in the cortex, deep to the sinus. The process enters the lumen of the subcapsular sinus via a pore (*arrows*) in the epithelial lining of its floor (FL). It is believed that antigen-transporting cells are nonphagocytic and that they trap antigens at the site of antigenic invasion and transport them to lymphatic nodules of lymph nodes, where they mature to become dendritic reticular cells. (From Szakal A, Homes K, Tew J. Transport of immune complexes from the subcapsular sinus to lymph node follicles on the surface of nonphagocytic cells, including cells with dendritic morphology. J Immunol 1983;131:1714–1717.)

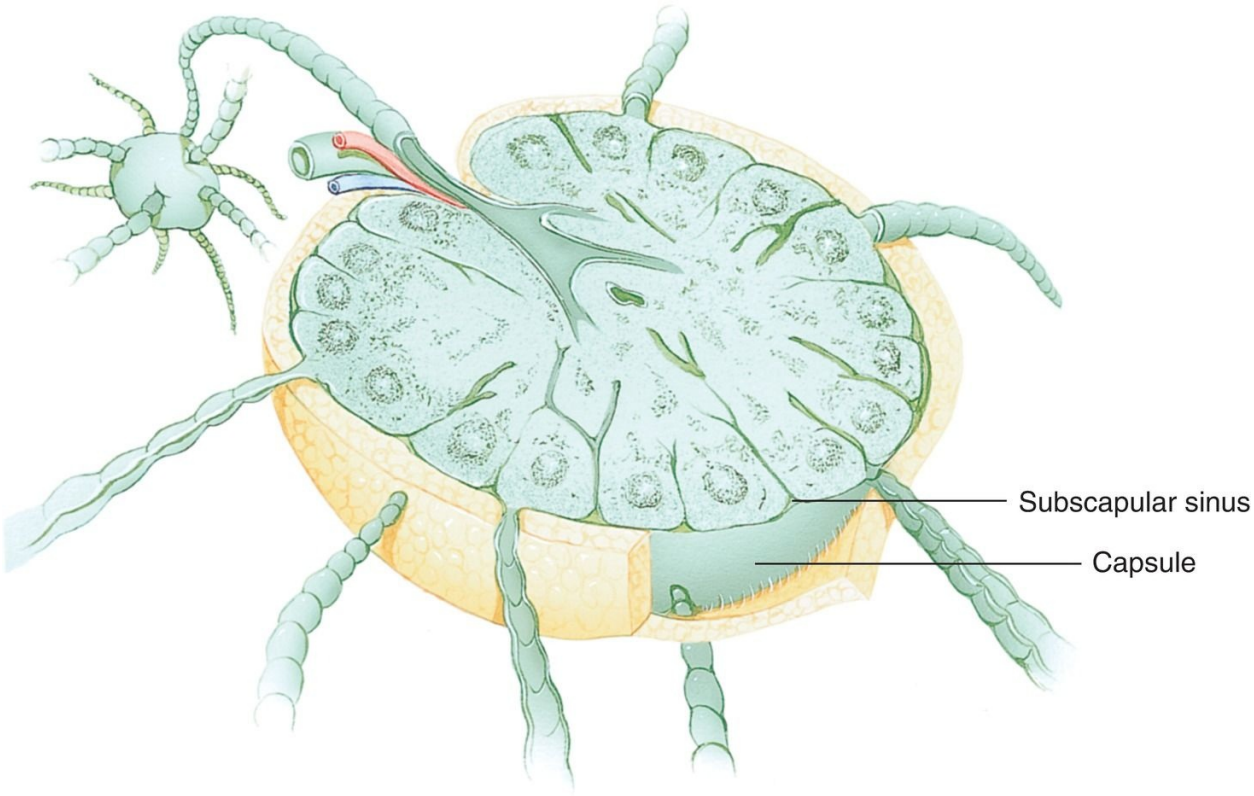

Lymph node

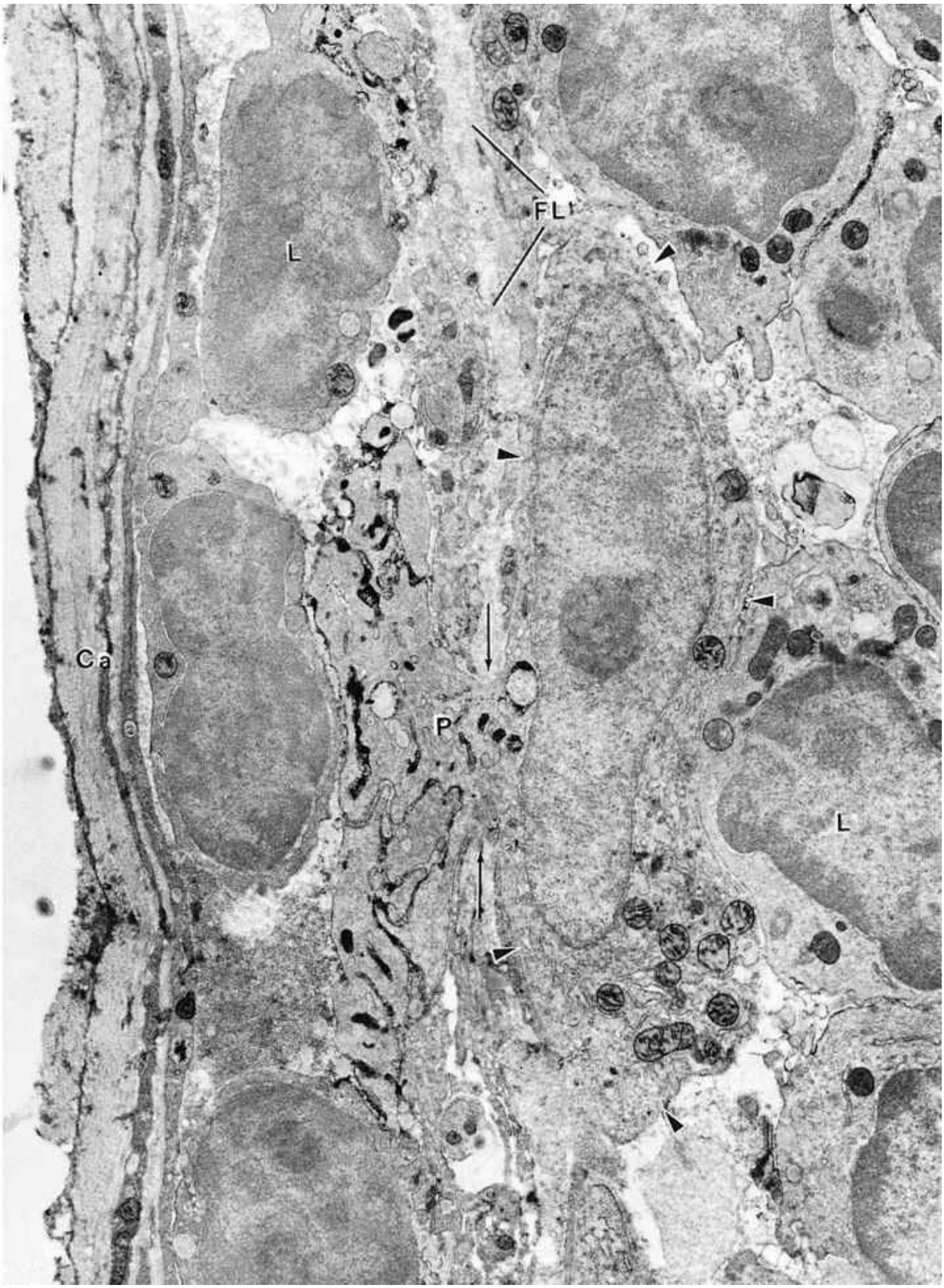
FL
L
Ca
P
L

FIGURE 1

PLATE 9-5 Thymus

FIGURE 1 Thymus. Human infant. Paraffin section. ×14.

The thymus of a prepubescent individual is a well-developed organ that displays its many characteristics to advantage. This photomicrograph presents a part of one lobe. It is invested by a thin connective tissue **capsule** (Ca) that incompletely subdivides the thymus into **lobules** (Lo) by connective tissue **septa** (Se). Each lobule possesses a darker staining peripheral **cortex** (C) and a lighter staining **medulla** (M). The medulla of one lobule, however, is continuous with that of other lobules. The connective tissue capsule and septa convey blood vessels into the medulla of the thymus. The thymus begins to involute in the postpubescent individual, and the connective tissue septa become infiltrated with adipocytes.

FIGURE 2 Thymus. Monkey. Plastic section. ×132.

The lobule of the thymus presented in this photomicrograph appears to be completely surrounded by connective tissue **septa** (Se); three-dimensional reconstruction would reveal this lobule to be continuous with surrounding **lobules** (Lo). Observe the numerous **blood vessels** (BV) in the septa as well as the darker staining **cortex** (C) and the lighter staining **medulla** (M). The characteristic light patches of the cortex correspond to the high density of epithelial reticular cells and macrophages (*arrows*). The darker staining structures are nuclei of the T-lymphocyte series. The medulla contains the characteristic **thymic corpuscles** (TC) as well as blood vessels, macrophages, and epithelial reticular cells.

FIGURE 3 Thymus. Monkey. Plastic section. ×270.

The center of this photomicrograph is occupied by the **medulla** (M) of the thymus, presenting a large **thymic** (**Hassall's**) **corpuscle** (TC), composed of

concentrically arranged **epithelial reticular cells** (ERC). The thymic medulla houses numerous **blood vessels** (BV), macrophages, **lymphocytes** (Ly), and occasional plasma cells.

FIGURE 4 Thymus. Monkey. Plastic section. ×540.

The cortex of the thymus is bounded externally by collagenous connective tissue **septa** (Se). The substance of the cortex is separated from the septa by a zone of **epithelial reticular cells** (ERC), recognizable by their pale nuclei. Additional ERC form a cellular reticulum, in whose interstices **lymphocytes** (Ly) develop into mature T lymphocytes. Numerous **macrophages** (Ma) are also evident in the cortex. These cells phagocytose lymphocytes destroyed in the thymus.

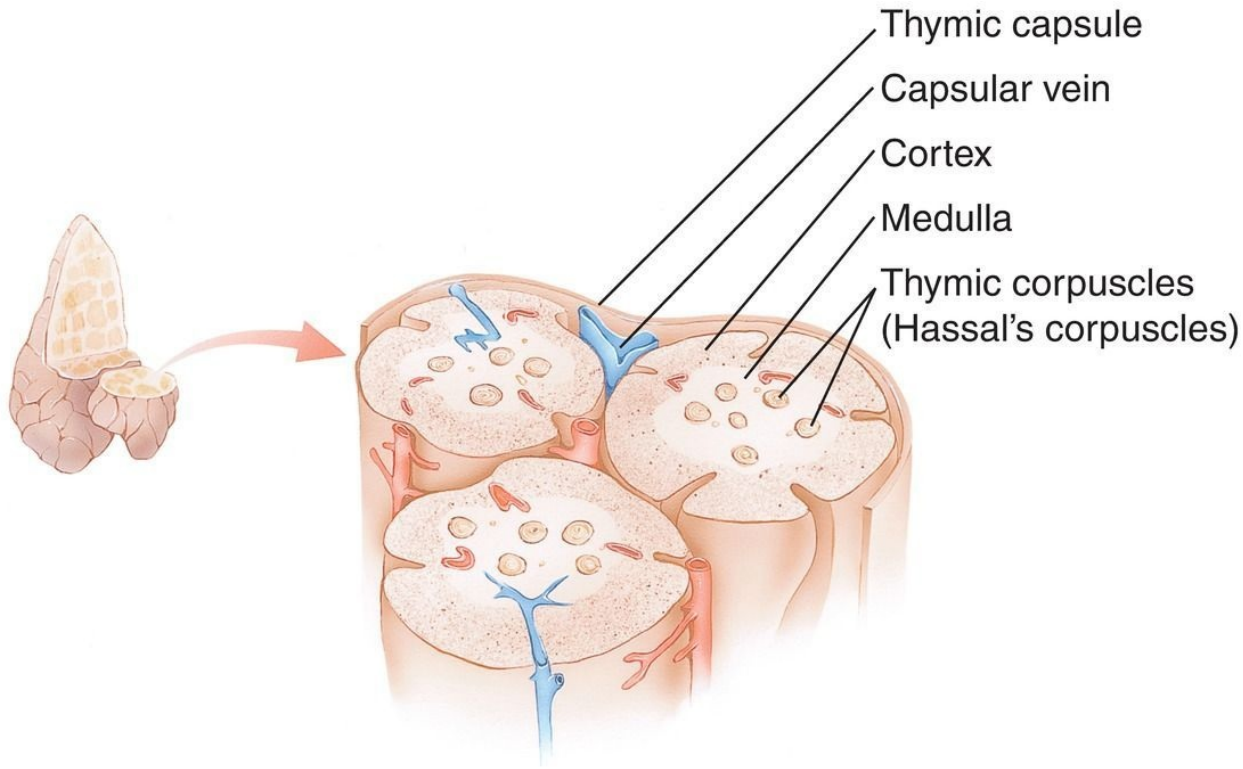

Thymus

KEY

BV	blood vessel	**Lo**	lobule	**Se**	septum
C	cortex	**Ly**	lymphocyte	**TC**	thymic corpuscle
Ca	capsule	**M**	medulla		
ERC	epithelial reticular cell	**Ma**	macrophage		

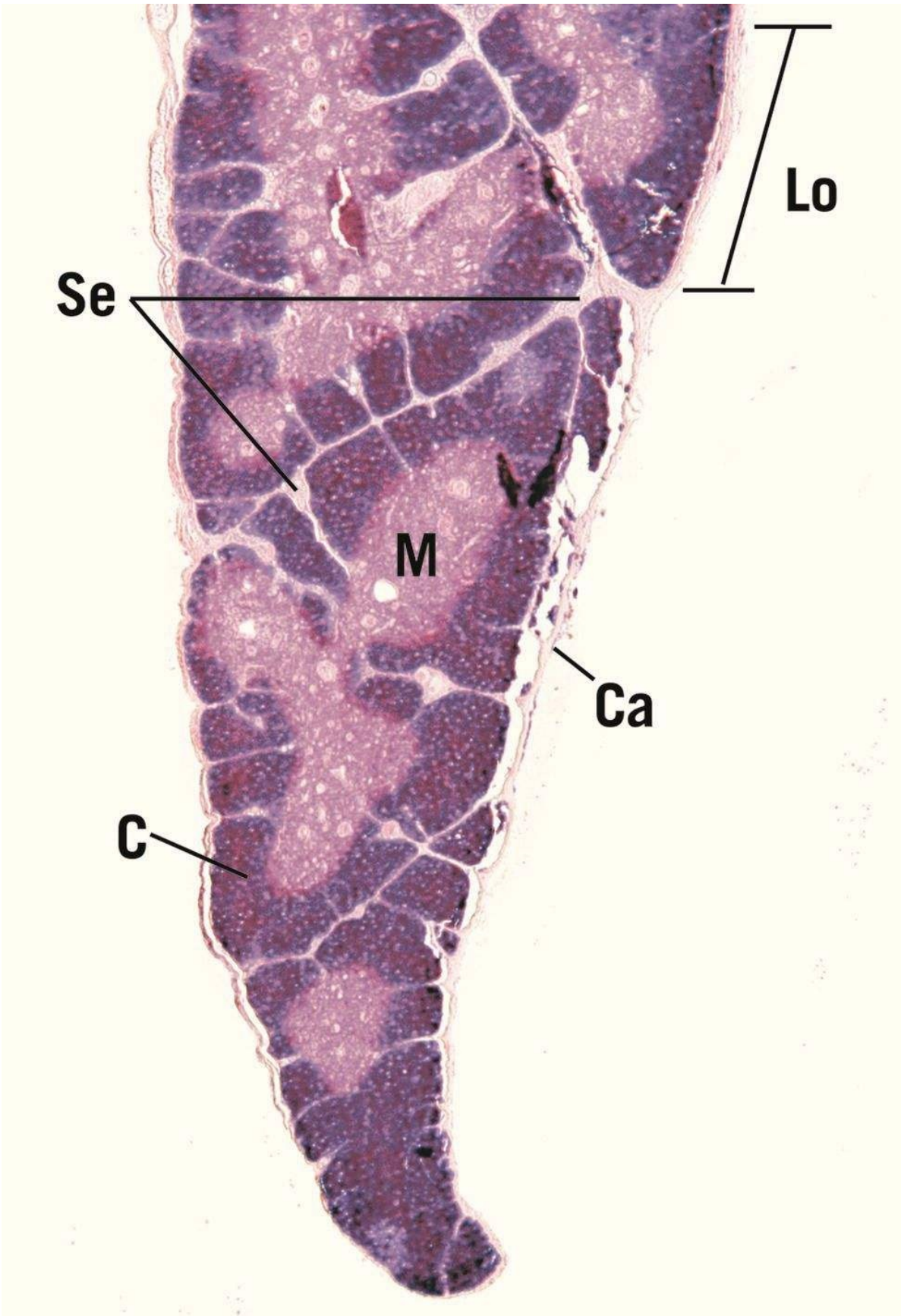
Lo
Se
M
Ca
C

FIGURE 1

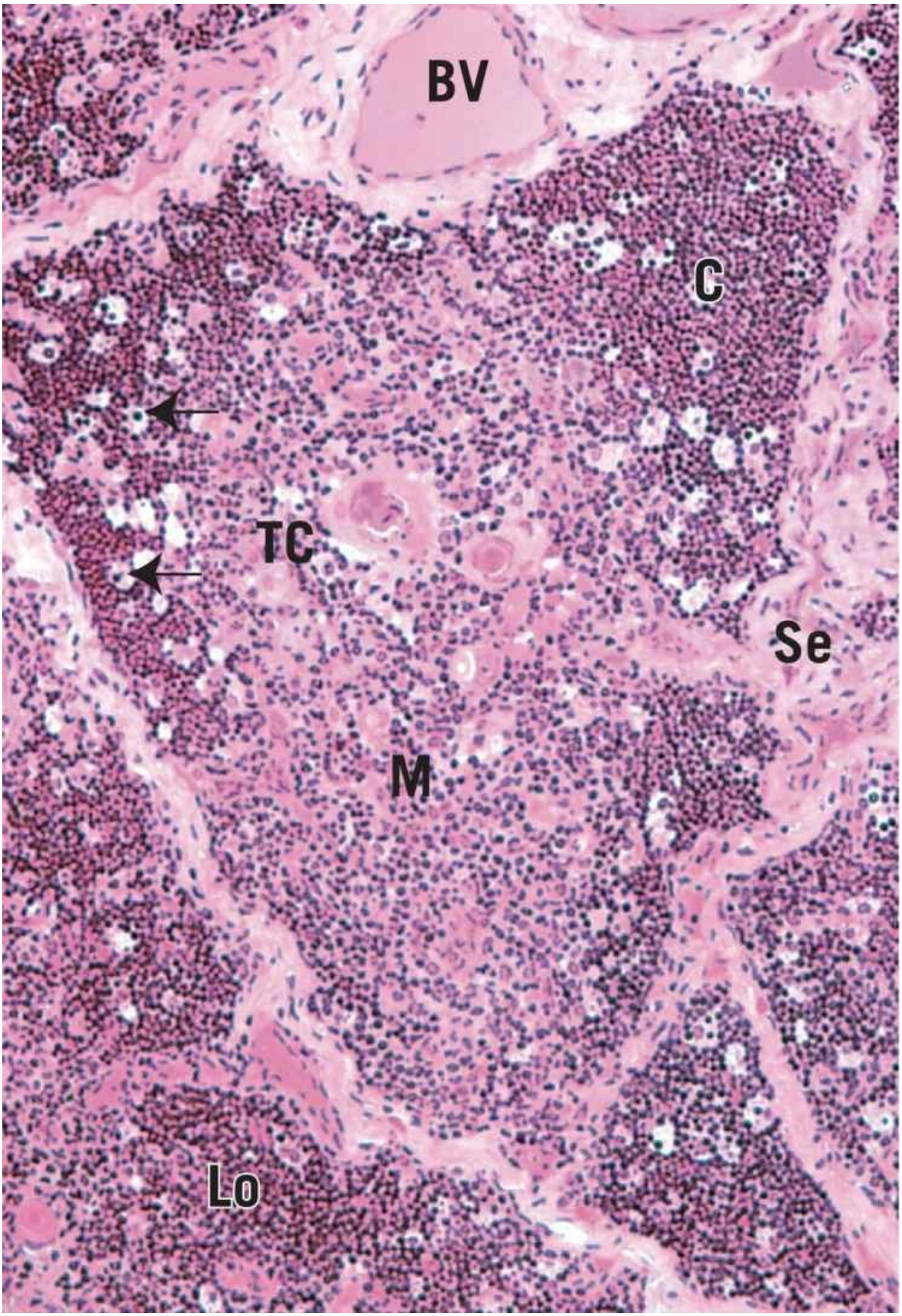
BV
C
TC
Se
M
Lo

FIGURE 2

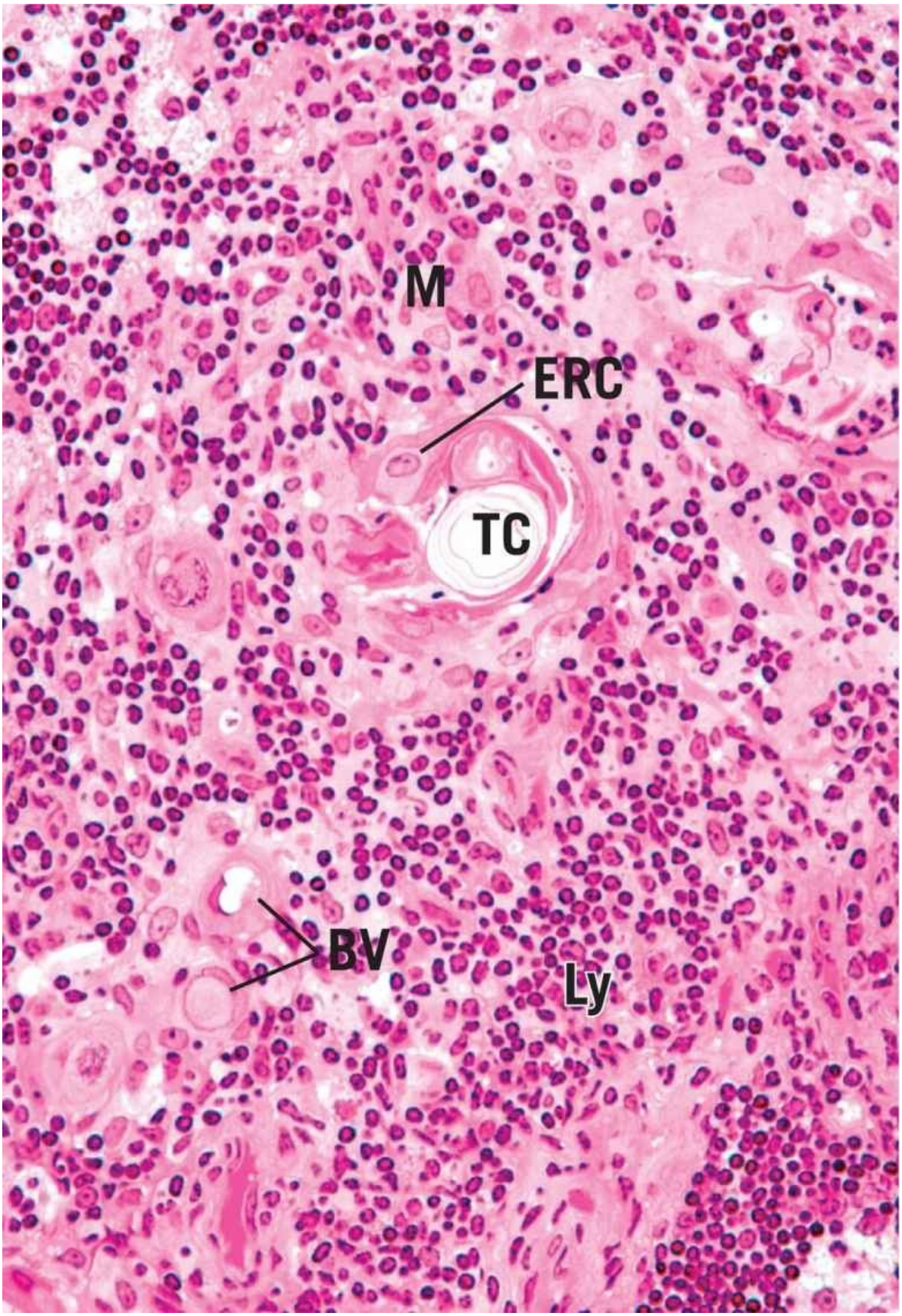
M
ERC
TC
BV
Ly

FIGURE 3

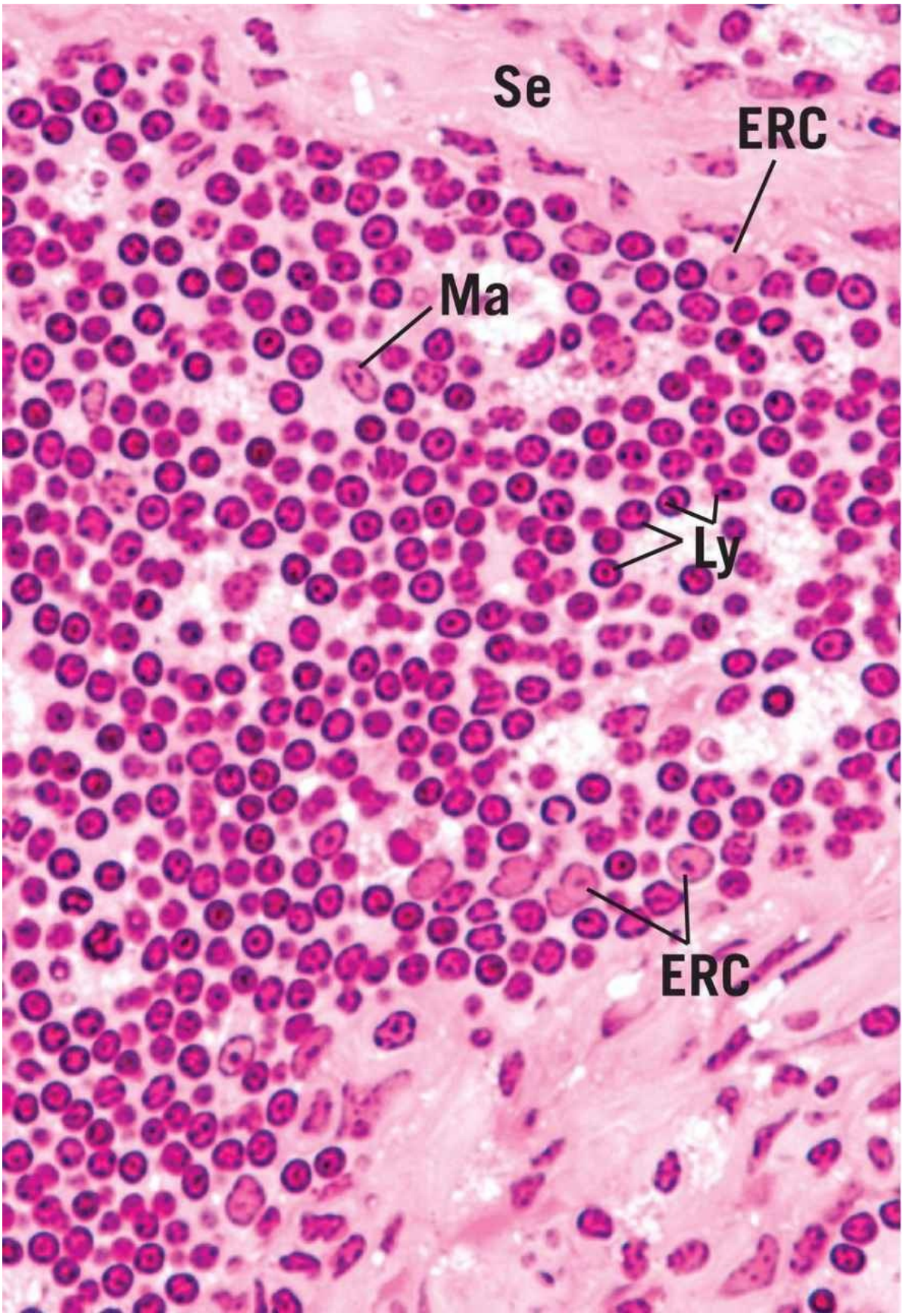
Se
ERC
Ma
Ly
ERC

FIGURE 4

PLATE 9-6 Spleen

FIGURE 1 Spleen. Human. Paraffin section. ×132.

The spleen, the largest lymphoid organ, possesses a thick collagenous connective tissue **capsule** (Ca). Since it lies within the abdominal cavity, it is surrounded by a simple squamous **epithelium** (E). Connective tissue **septa** (SE), derived from the capsule, penetrate the substance of the spleen, conveying **blood vessels** (BV) into the interior of the organ. Histologically, the spleen is composed of **white pulp** (WP) and **red pulp** (RP). White pulp is arranged as a cylindrical, multilayered sheath of **lymphocytes** (Ly) surrounding a blood vessel known as the **central artery** (CA). The red pulp consists of **sinusoids** (S) meandering through a cellular tissue known as **pulp cords** (PC). The white pulp of the spleen is found in two different arrangements. The one represented in this photomicrograph is known as a **periarterial lymphatic sheath** (PALS), composed mostly of T lymphocytes. The zone of lymphocytes at the junction of the periarterial lymphatic sheath and the red pulp is known as the **marginal zone** (MZ).

FIGURE 2 Spleen. Monkey. Plastic section. ×132.

Lying within the **periarterial lymphatic sheaths** (PALS) of the spleen, a second arrangement of white pulp may be noted, namely, **lymphatic nodules** (LN), bearing a **germinal center** (Gc). Lymphatic nodules frequently occur at branching of the **central artery** (CA). Nodules are populated mostly by B lymphocytes (*arrows*), which account for the dark staining of the **corona** (CO). The germinal center is the site of active production of B lymphocytes during an antigenic challenge. The **marginal zone** (MZ), also present around lymphatic nodules, is the region where lymphocytes leave the small capillaries and first enter the connective tissue spaces of the spleen. It is from here that T lymphocytes migrate to the periarterial lymphatic sheaths, whereas B lymphocytes seek out lymphatic nodules. Both the marginal zone and the white pulp are populated with numerous macrophages and antigen-presenting cells

(*arrowheads*), in addition to lymphocytes.

FIGURE 3 Spleen. Monkey. Plastic section. ×540.

The red pulp of the spleen, presented in this photomicrograph, is composed of **splenic sinusoids** (S) and **pulp cords** (PC). The splenic sinusoids are lined by a discontinuous type of epithelium, surrounded by an unusual arrangement of **basement membrane** (BM) that encircles the sinusoids in a discontinuous fashion. Sinusoids contain numerous **blood cells** (BC). **Nuclei** (N) of the sinusoidal lining cells bulge into the lumen. The regions between sinusoids are occupied by pulp cords, rich in macrophages, reticular cells, and plasma cells. The vascular supply of the red pulp is derived from penicillar arteries, which give rise to **arterioles** (AR), whose **endothelial cells** (EC) and **smooth muscle** (SM) cells are evident in the center of this field.

FIGURE 4 Spleen. Human. Silver stain. Paraffin section. ×132.

The connective tissue framework of the spleen is demonstrated by the use of silver stain, which precipitates around reticular fibers. The **capsule** (Ca) of the spleen is pierced by **blood vessels** (BV) that enter the substance of the organ via trabeculae. The **white pulp** (WP) and **red pulp** (RP) are clearly evident. In fact, the lymphatic nodule presents a well-defined **germinal center** (Gc) as well as a **corona** (CO). The **central artery** (CA) is also evident in this preparation. **Reticular fibers** (**RF**), which form an extensive network throughout the substance of the spleen, are attached to the capsule and to the trabeculae.

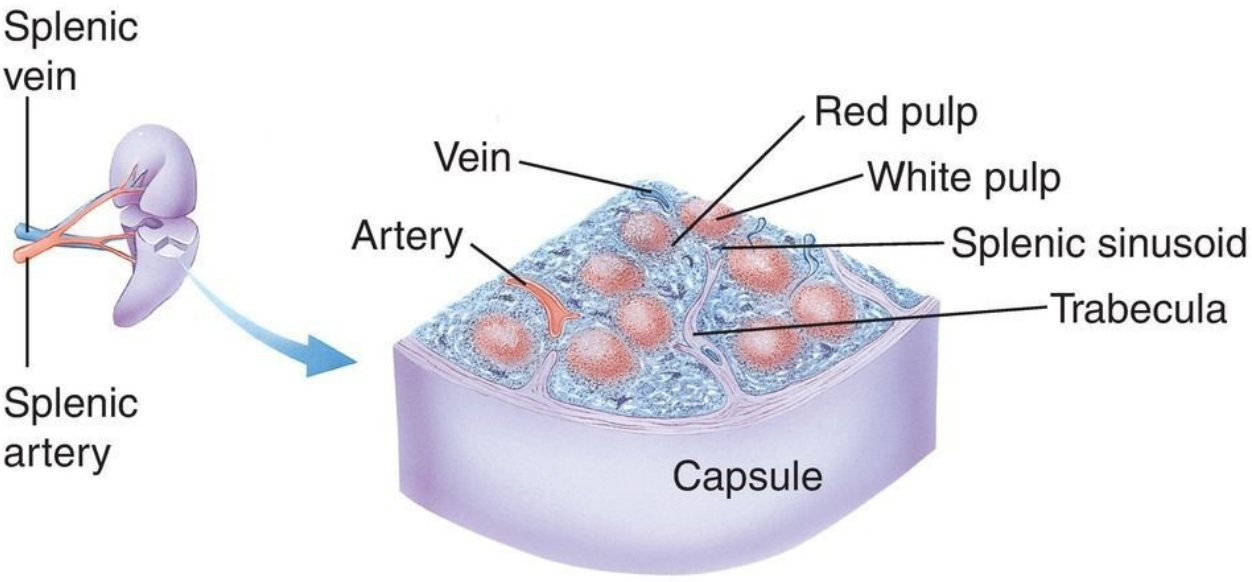

Spleen

KEY

AR	arteriole	**EC**	endothelial cell	**PC**	pulp cord
BC	blood cell	**GC**	germinal center	**RF**	reticular fiber
BM	basement membrane	**LN**	lymphatic nodule	**RP**	red pulp
BV	blood vessel	**Ly**	lymphocyte	**S**	sinusoid
Ca	capsule	**MZ**	marginal zone	**SE**	septum
CA	central artery	**N**	nucleus	**SM**	smooth muscle
CO	corona	**PALS**	periarterial lymphatic sheath	**T**	trabeculae
E	epithelium			**WP**	white pulp

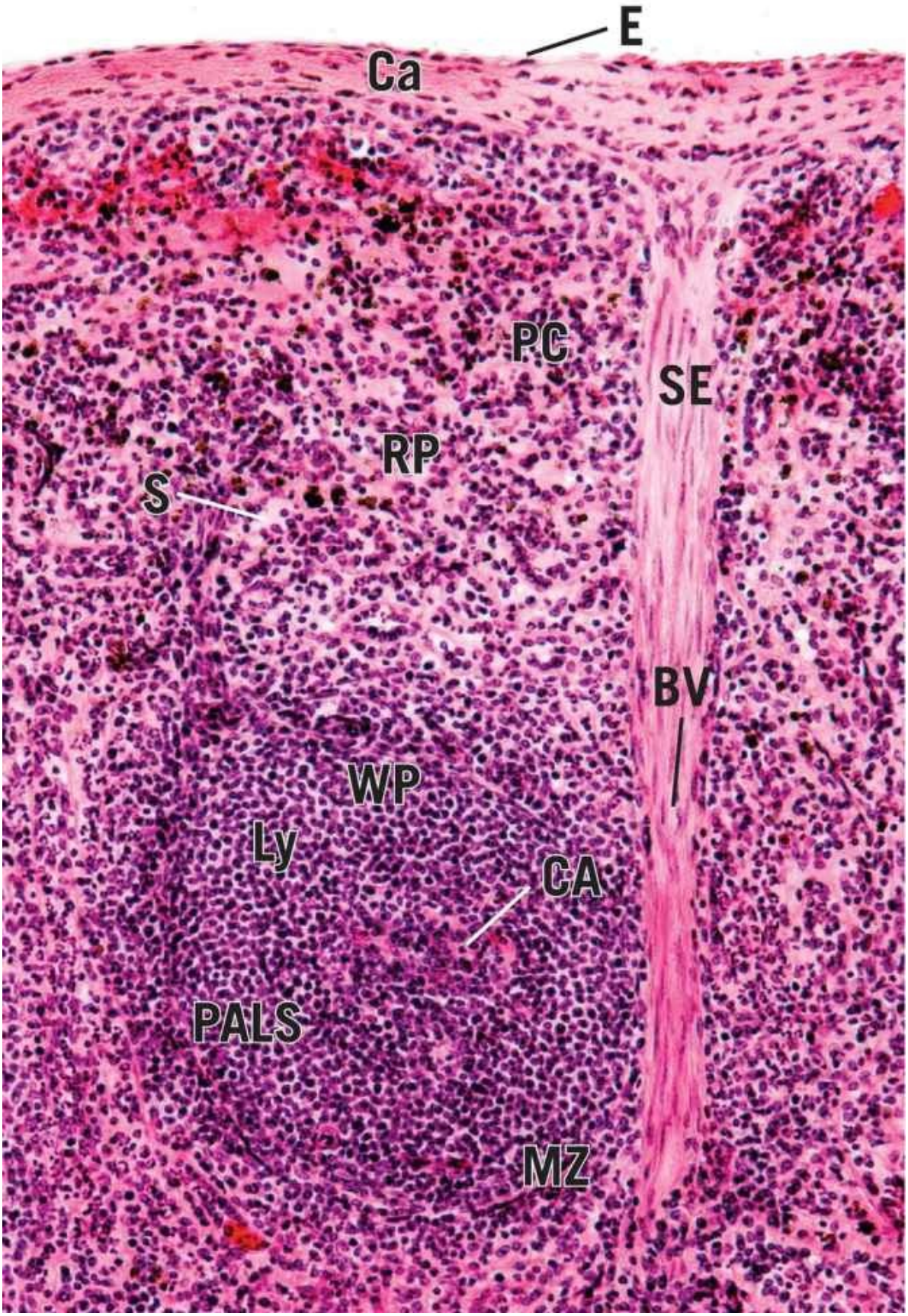
E
Ca
PC
SE
RP
S
BV
WP
Ly
CA
PALS
MZ

FIGURE 1

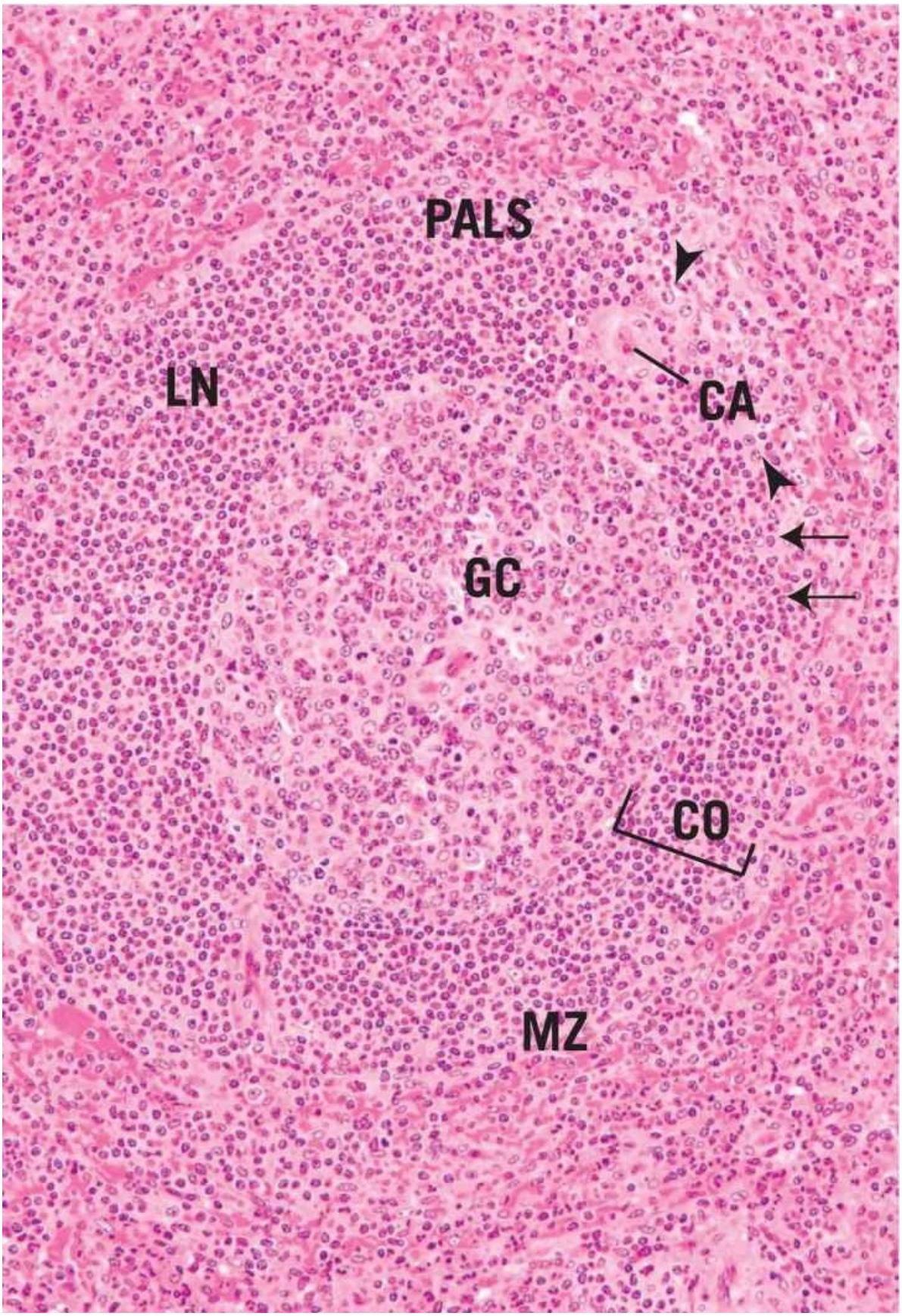
PALS
LN
CA
GC
CO
MZ

FIGURE 2

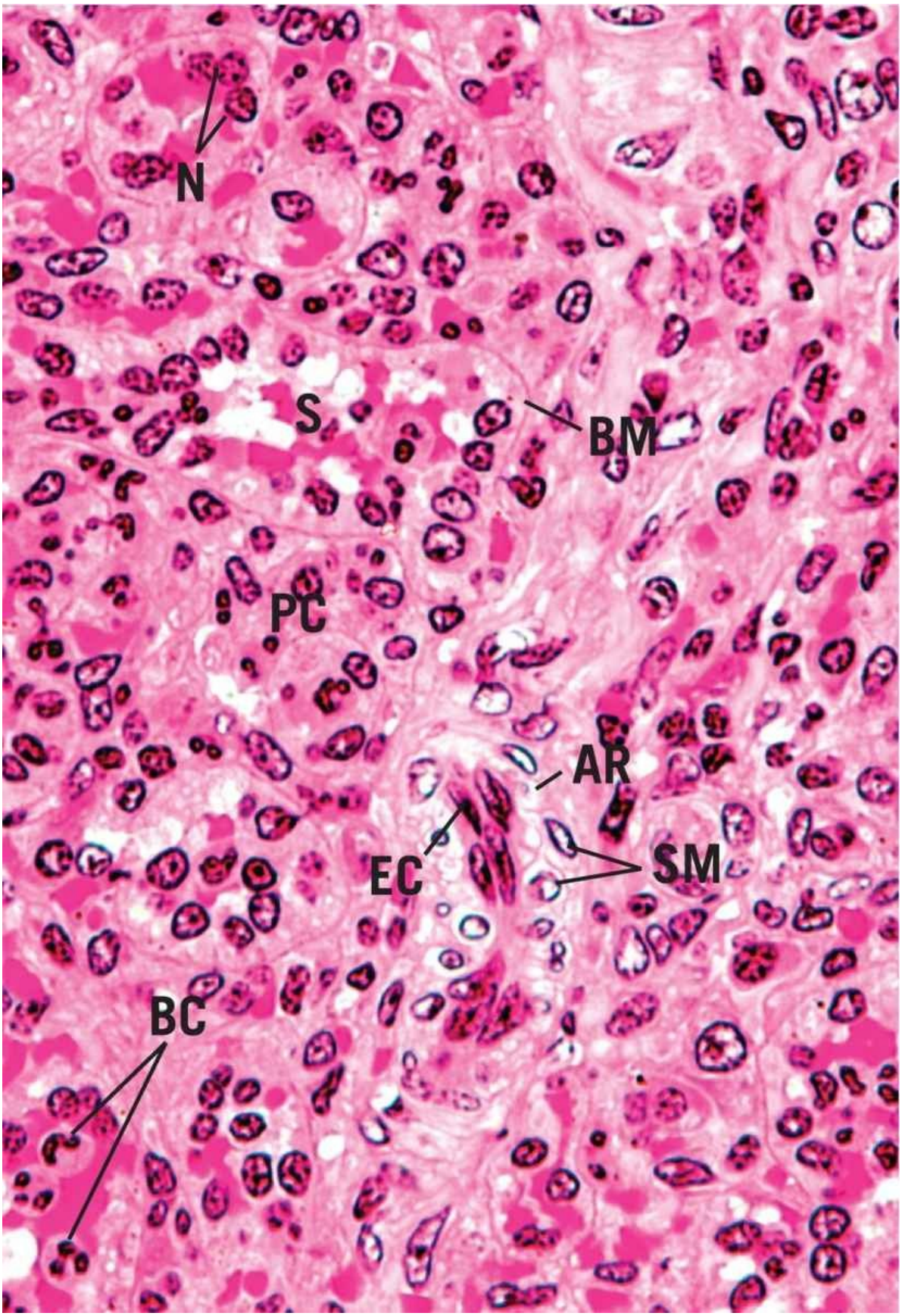
N
S
BM
PC
AR
EC
SM
BC

FIGURE 3

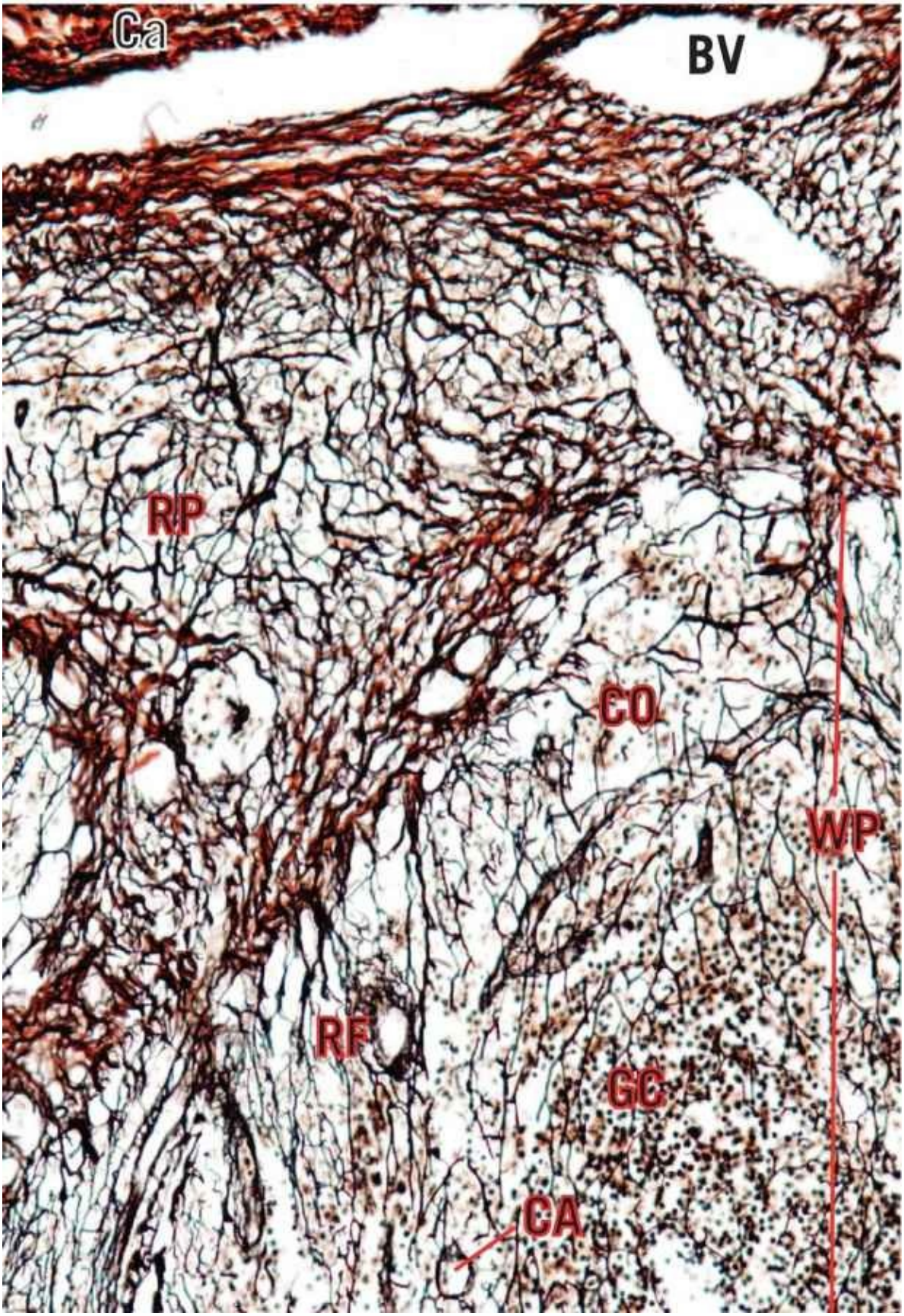
Ca
BV
RP
CO
WP
RF
GC
CA

FIGURE 4

Selected Review of Histologic Images

REVIEW PLATE 9-1

FIGURE 1 Lymph node. Human adult. Paraffin section. ×56.

This low-magnification photomicrograph of a human lymph node demonstrates that it is surrounded by **adipose tissue** (fat). The **capsule** (Ca) of the lymph node is composed of dense irregular collagenous connective tissue. Note the **subcapsular** (*arrowhead*) and the **paratrabecular sinuses** (*arrow*) as well as the **lymphoid nodules** (LN), secondary nodules in this instance, in the **cortex** (Co). The **paracortex** (PC) is the T-cell–rich area located between the cortex and the **medulla** (Me).

FIGURE 2 Lymph node. Human adult. Paraffin section. ×132.

This is a higher-magnification photomicrograph of the cortex of the lymph node in the previous photomicrograph. Note the **capsule** (Ca), the **subcapsular sinus** (ScS), as well as the **paratrabecular sinus** (PtS). The B-cell–rich **corona** (Cn) and **germinal center** (GC) of the secondary lymphoid nodule are well defined. The **paracortex** (PC) is the T-cell–rich area just below the lymphoid nodule.

FIGURE 3 Lymph node medulla. Human adult. Paraffin section. ×132.

This is a higher-magnification photomicrograph of the medulla of the lymph

node in Figure 1 of this Review Plate. Note that the **medullary cords** (MC) are interspersed with the **medullary sinuses** (S). Trabeculae house **blood vessels** (BV) in the medulla.

FIGURE 4 Palatine tonsil. Human. Paraffin section. ×132.

The palatine tonsils, located on either side of the base of the tongue, are composed of **primary lymphoid nodules** (LN), many with germinal centers (secondary nodules). Each tonsil is covered by a **stratified squamous epithelium** (E). **Connective tissue trabeculae** (CT) arise from the capsule at the base of the tonsil carrying blood vessels into its substance. The numerous dark dots are the nuclei of **lymphocytes** (Ly).

KEY

BV	blood vessel	**E**	stratified squamous epithelium	**Me**	medulla
Ca	capsule			**LN**	lymphoid nodule
Co	cortex	**fat**	adipose tissue	**PC**	paracortex
Cn	corona	**GC**	germinal center	**PtS**	paratrabecular sinus
CT	connective tissue trabecula	**Ly**	lymphocyte	**S**	medullary sinus
		MC	medullary cord	**ScS**	subcapsular sinus

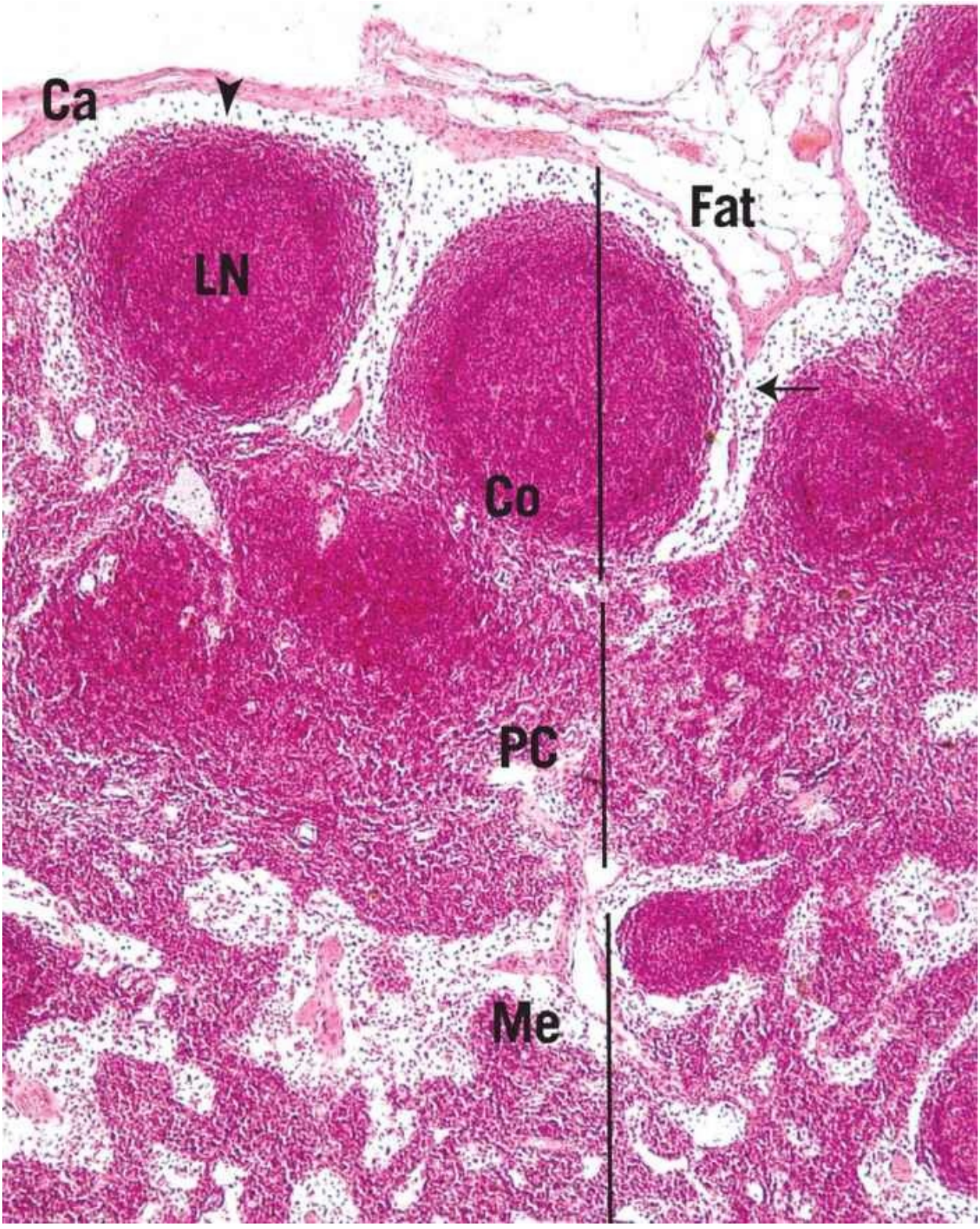

FIGURE 1

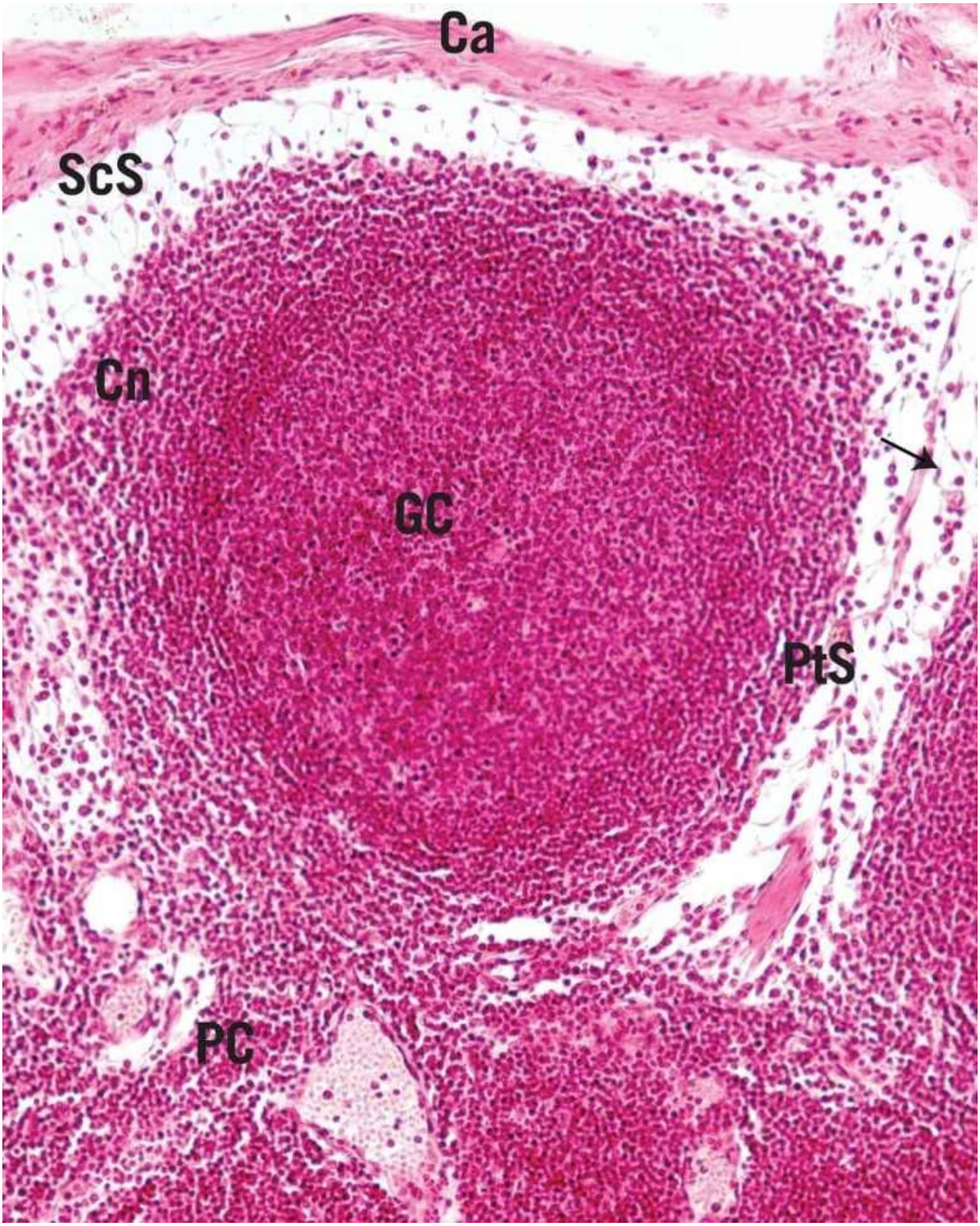

FIGURE 2

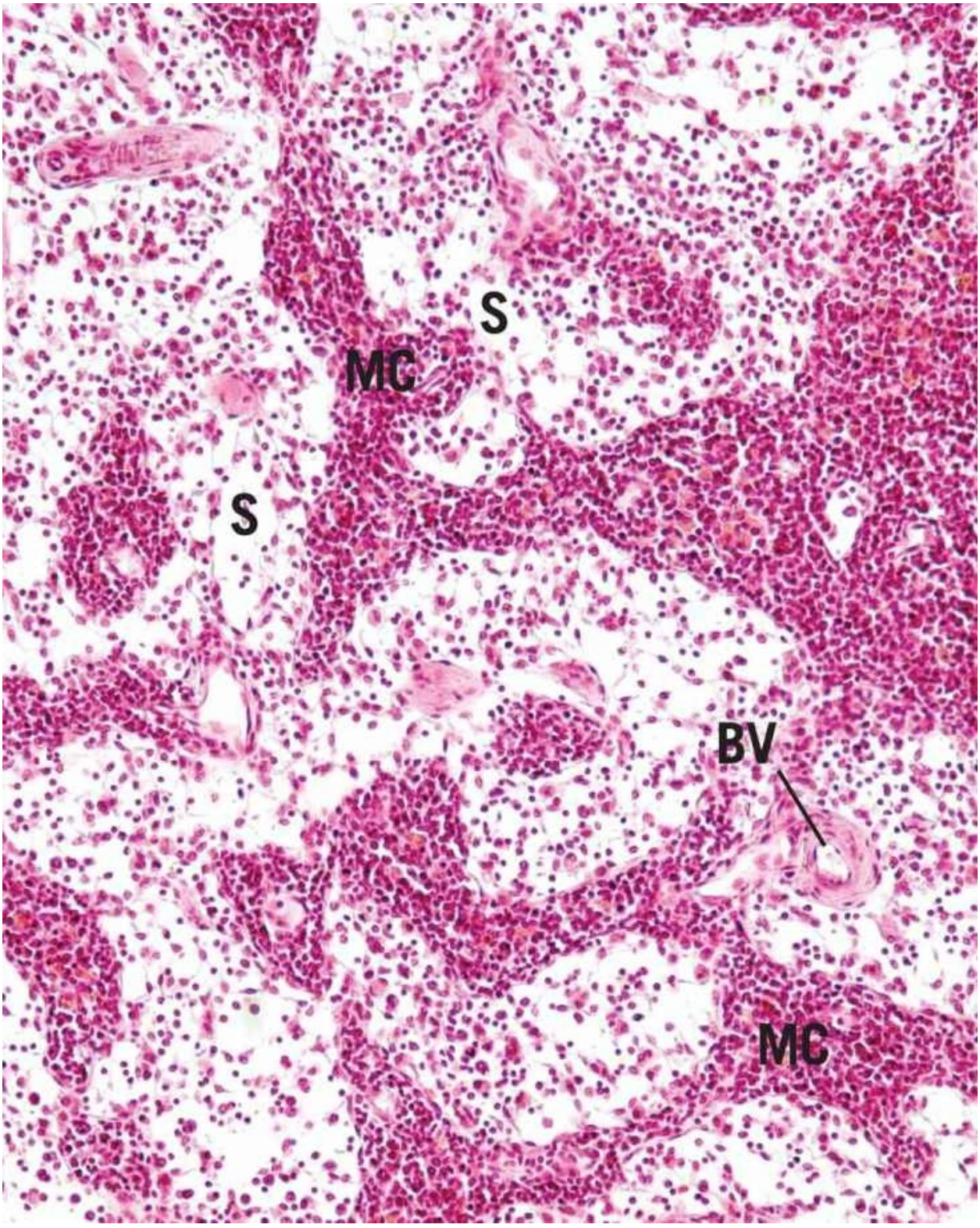

FIGURE 3

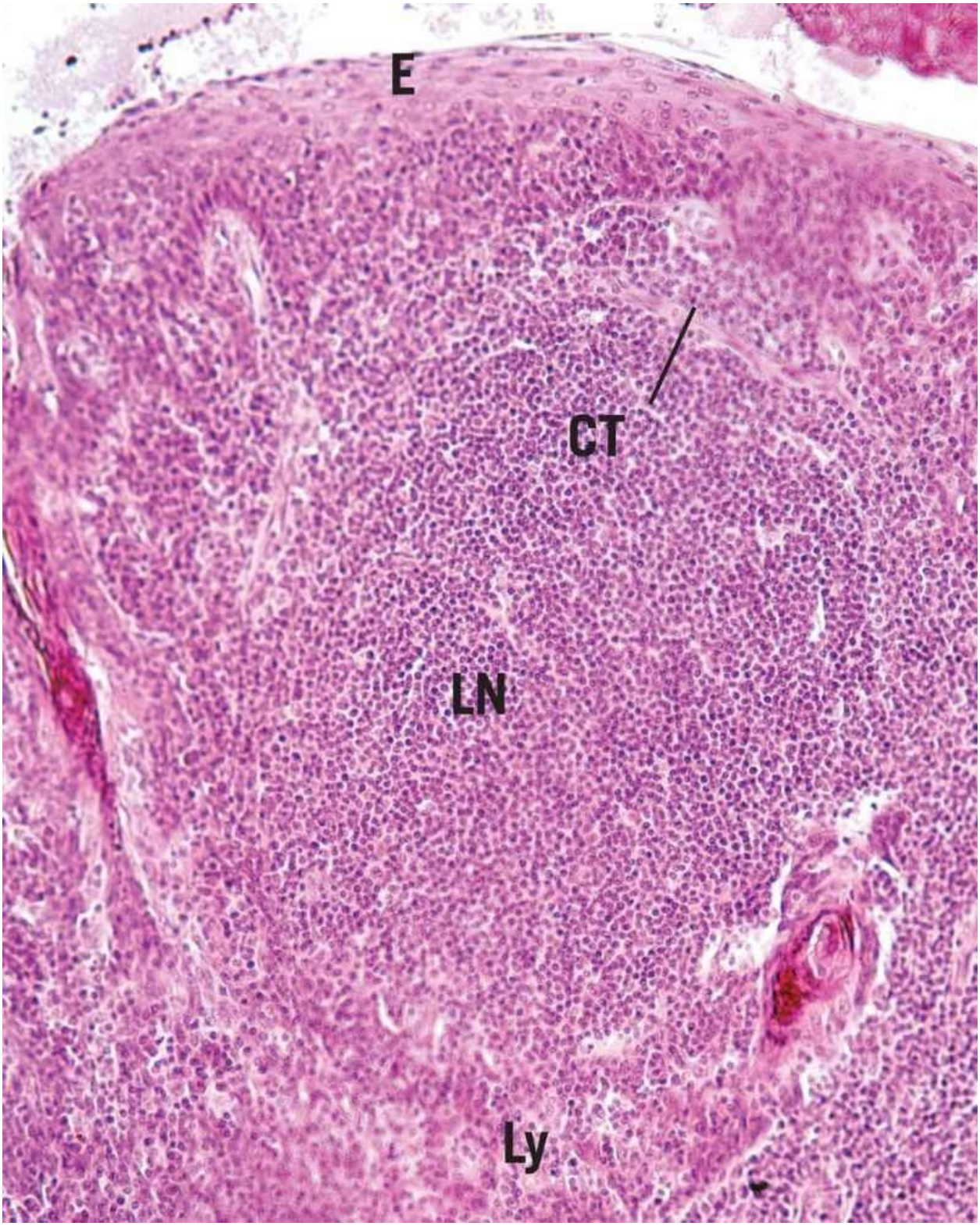

FIGURE 4

REVIEW PLATE 9-2

FIGURE 1 Thymus. Human adult. Paraffin section. ×270.

This is a photomicrograph of three adjoining lobules of a human adult thymus. Note that **septa** (Se) arise from the connective tissue **capsule** (Ca) and separate the thymic lobe into lobules. The separation of the two lobules on the left-hand side is evident by the connective tissue septum at the "Se" label marker. The darker **cortex** (Co) is occupied by large numbers of thymocytes (T cells in various stages of development) as well as by numerous macrophages and **epithelial reticular cells** (*arrows*). The **medulla** (Me) is lighter staining than the cortex, and it is clearly evident that the medullae of the two adjacent lobules are continuous with each other.

FIGURE 2 Thymus medulla. Human adult. Paraffin section. ×540.

This is a photomicrograph of the human thymic adult medulla. Note the presence of **thymic corpuscles** (TC) as well as the presence of **macrophages** (Ma) and **epithelial reticular cells** (ERC). At this magnification, the two cells are easily distinguishable from each other because the epithelial reticular cells possess lighter staining nucleoli with finer chromatin material than that of the macrophage.

FIGURE 3 Spleen. Human. Paraffin section. ×56.

This low-magnification photomicrograph of the human spleen displays its dense irregular collagenous connective tissue **capsule** (Ca) covered by a simple squamous epithelium, the peritoneum. **Septa** (Se) arising from the capsule convey blood vessels, arterial vessels into and venous vessels out of the spleen. Instead of the cortex and medulla, the spleen is subdivided into **white pulp** (WP) composed mostly of lymphocytes and **red pulp** (RP) composed mostly of venous sinusoids. The boundary between the red and white pulps is known as the marginal zone. The white pulp is organized into lymphoid nodules (mostly B

cells) and **periarterial lymphatic sheath** (PALS), composed mostly of T cells. The center of the PALS is occupied by a **central arteriole** (CA).

FIGURE 4 Spleen. Human. Paraffin section. ×270.

This photomicrograph is a higher magnification of a lymphoid nodule similar to the lymphoid nodules of the previous figure. Note that the **corona** (Co) of the lymphoid nodule is surrounded by the **periarterial lymphatic sheath** (PALS), which, in turn, is surrounded by the **marginal zone** (MZ). The **red pulp** (RP) and a piece of the **septum** (Se) are also identified.

KEY

Ca	capsule	**Ma**	macrophage	**RP**	red pulp
CA	central arteriole	**Me**	medulla	**Se**	septum
Co	cortex	**MZ**	marginal zone	**TC**	thymic corpuscle
Cn	corona	**PALS**	periarterial lymphatic sheath	**WP**	white pulp
ERC	epithelial reticular cell				

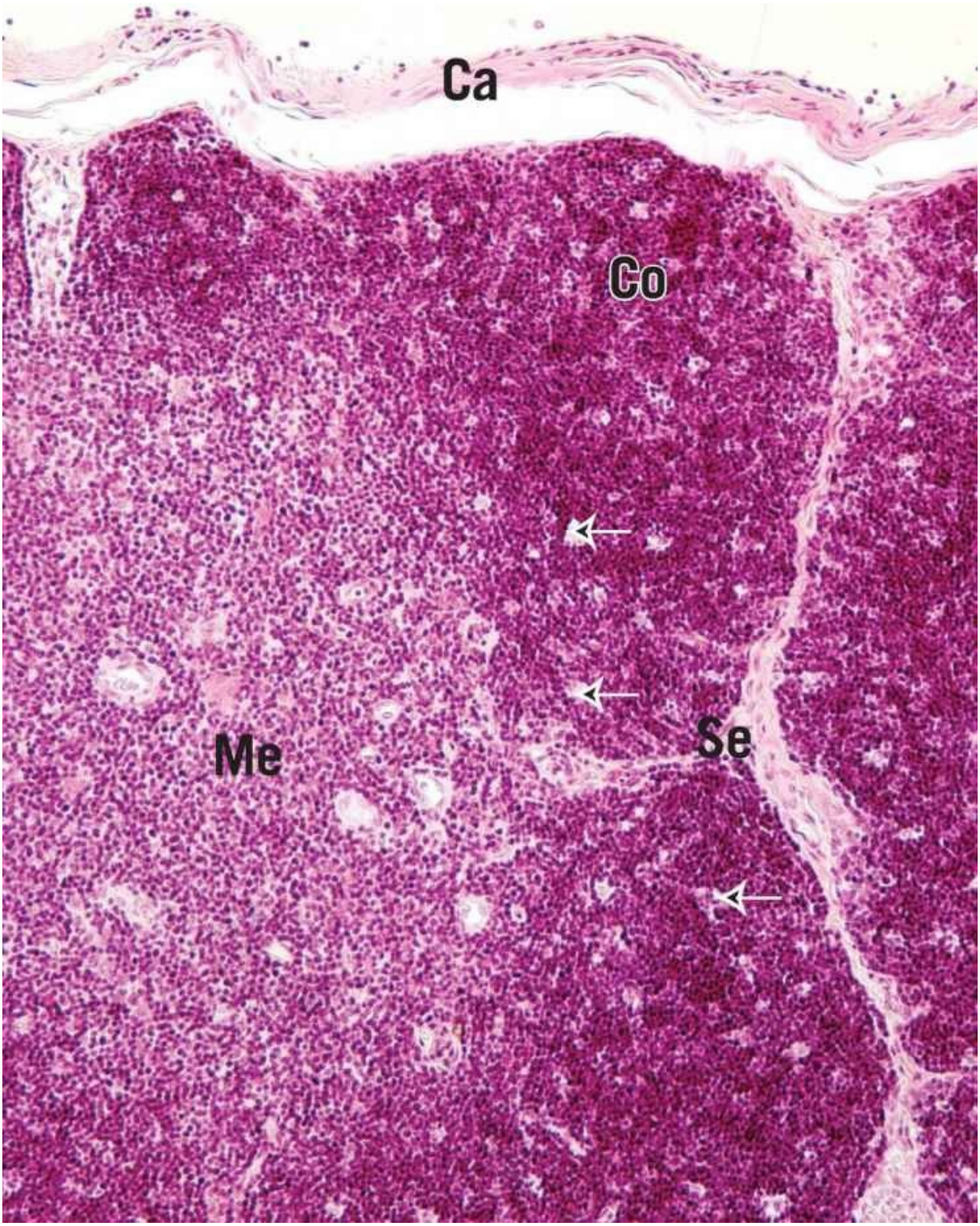

FIGURE 1

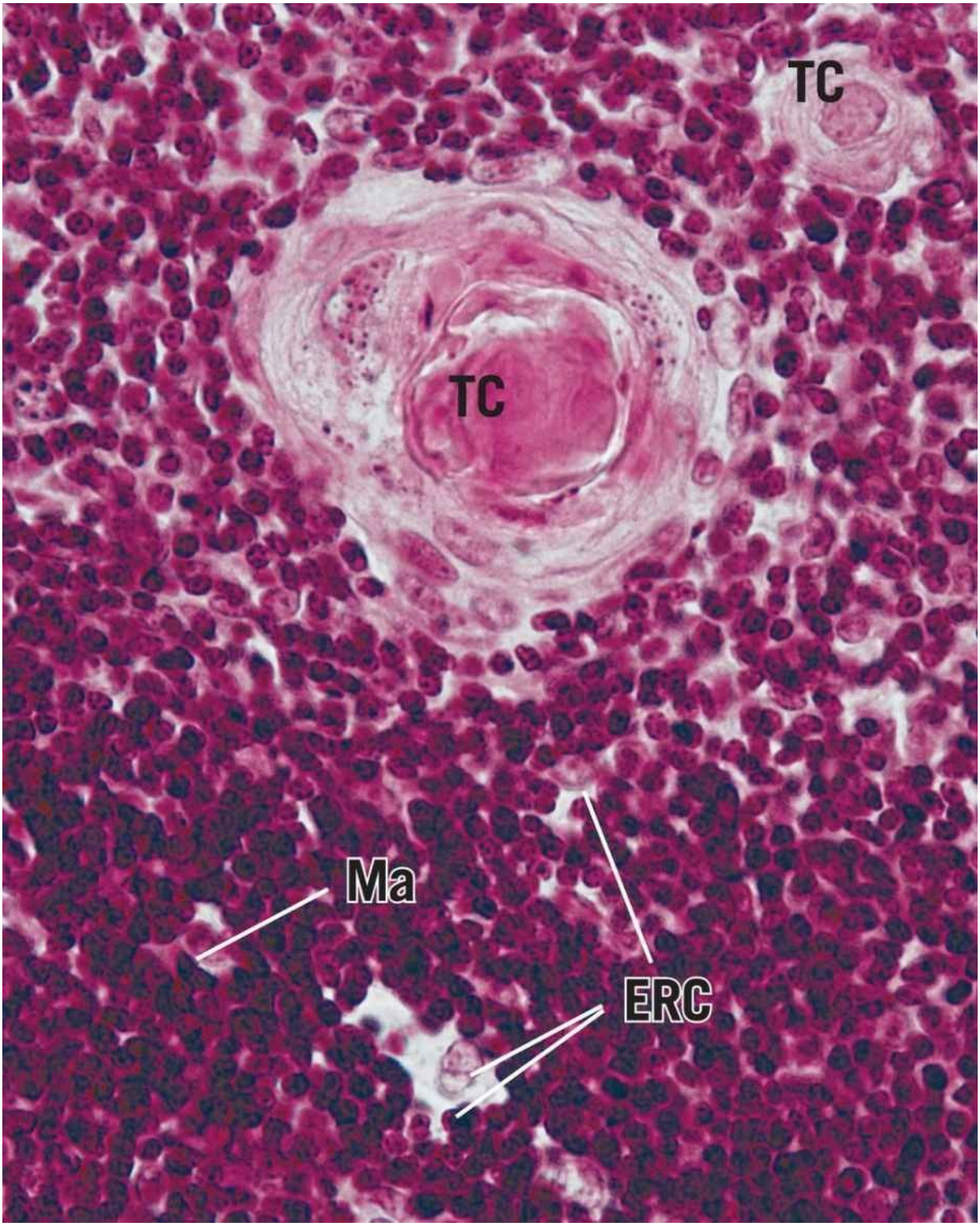

FIGURE 2

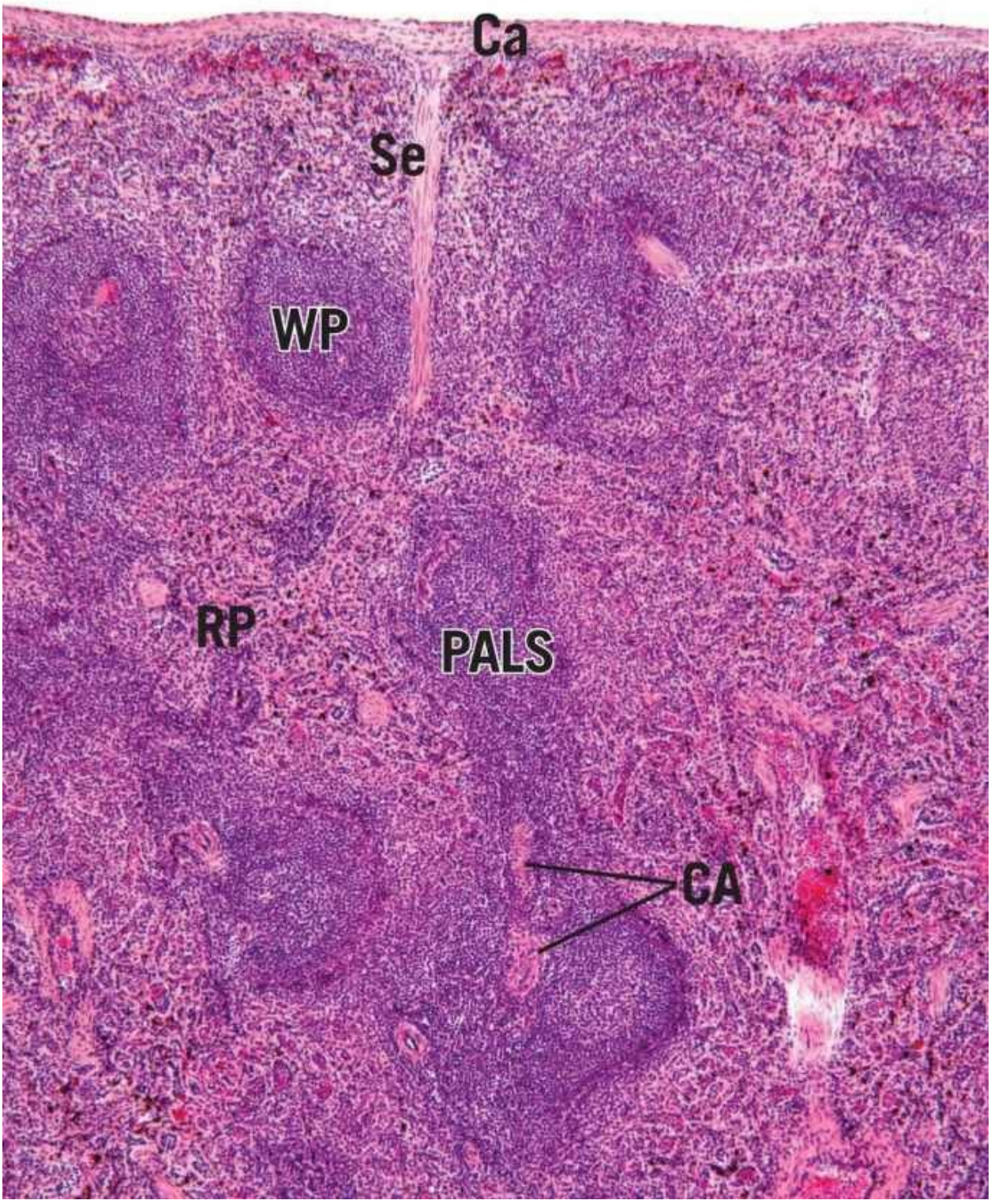

FIGURE 3

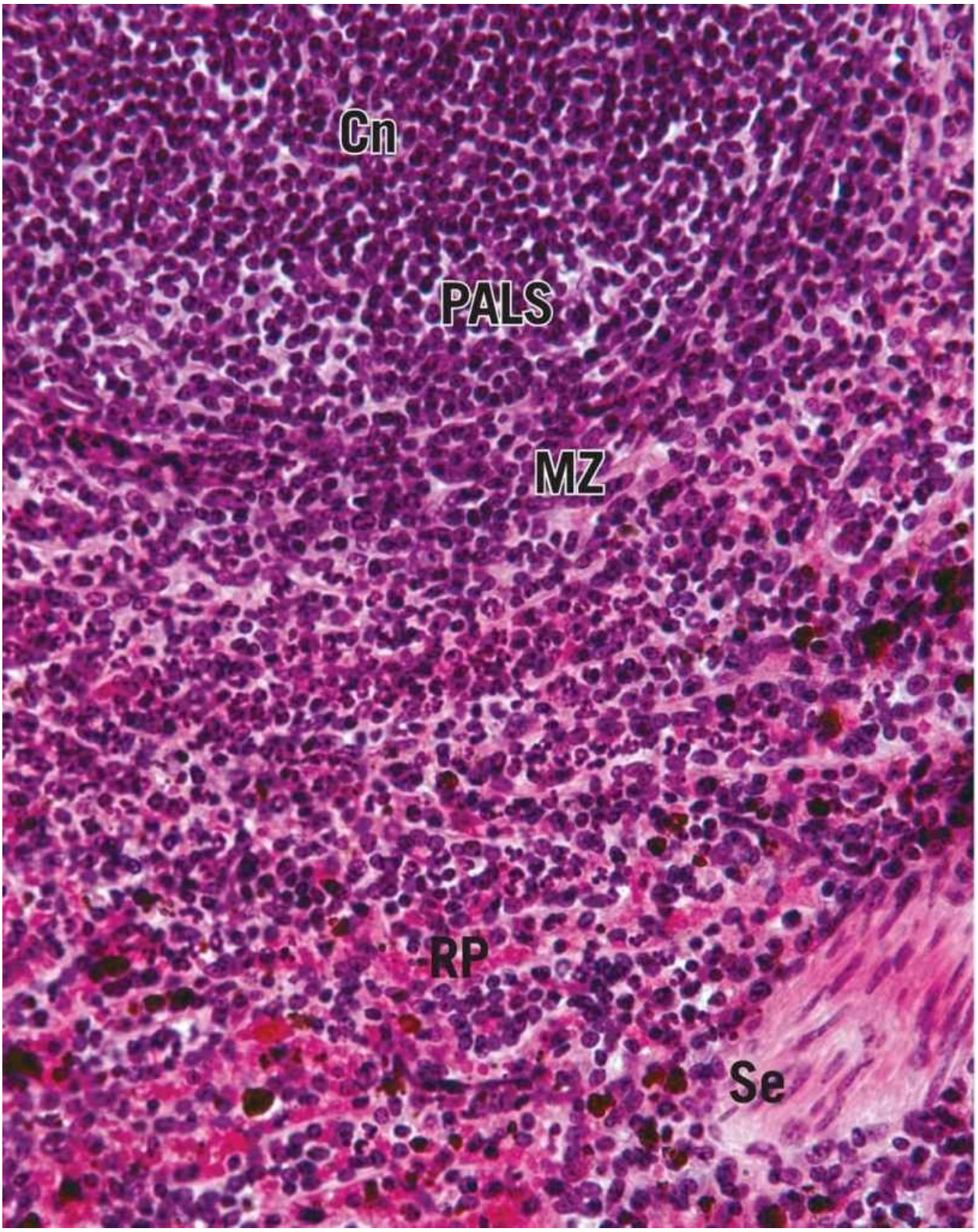

FIGURE 4

Summary of Histological Organization

Lymphoid tissue consists of **diffuse** and **nodular lymphoid tissue**. The principal cell of lymphoid tissue is the **lymphocyte**, of which there are two major categories: **B lymphocytes** and **T lymphocytes**. Additionally, **macrophages**, **reticular cells**, **plasma cells**, **dendritic cells**, and **antigen-presenting cells** perform important functions in lymphatic tissue.

I. LYMPH NODE

A. Capsule

The **capsule**, usually surrounded by **adipose tissue**, is composed of dense irregular **collagenous connective tissue** containing some **elastic fibers** and **smooth muscle**. **Afferent lymphatic vessels** enter the convex aspect; **efferent lymphatics** and **blood vessels** pierce the **hilum**.

B. Cortex

The **cortex** of a lymph node is characterized by the presence of **lymphatic nodules** (primary follicles), which have a dark **corona**, predominantly occupied by **B lymphocytes**, and lighter staining **germinal centers** (secondary follicles), housing activated **B lymphoblasts**, **macrophages**, and **dendritic reticular cells**. Connective tissue **trabeculae** subdivide the cortex into incomplete compartments. **Subcapsular** and **cortical sinuses** possess **lymphocytes**, **reticular cells**, and **macrophages**.

C. Paracortex

The **paracortex** is the zone between the cortex and medulla, composed primarily of **T lymphocytes**. **Postcapillary venules**, with their characteristic **cuboidal endothelium**, are present.

D. Medulla

The **medulla** displays connective tissue **trabeculae**, **medullary cords** (composed of macrophages, plasma cells, and lymphocytes), and **medullary sinusoids** lined by discontinuous **endothelial cells**. **Lymphocytes**, **plasma cells**, and **macrophages** are the common cell types in the lumina of sinusoids. The region of the **hilum** is distinguished by the thickened capsule and lack of lymphatic nodules.

E. Reticular Fibers

With the use of special stains, such as silver stains, an extensive network of **reticular fibers** may be demonstrated to constitute the framework of lymph nodes.

II. TONSILS

A. Palatine Tonsils

1. Epithelium

Covered by **stratified squamous nonkeratinized epithelium** that extends into the **tonsillar crypts**. **Lymphocytes** may migrate through the epithelium.

2. Lymphatic Nodules (Lymphoid Nodules)

Surround **crypts** and frequently display **germinal centers**.

3. Capsule

Dense, irregular collagenous connective tissue **capsule** separates the tonsil from the underlying pharyngeal wall musculature. **Septa**, derived from the capsule, extend into the tonsil.

4. Glands

Not present.

B. Pharyngeal Tonsils

1. Epithelium

For the most part, **pseudostratified ciliated columnar epithelium** (infiltrated

by lymphocytes) covers the free surface, as well as the folds that resemble crypts.

2. Lymphatic Nodules (Lymphoid Nodules)

Most **lymphatic nodules** possess **germinal centers**.

3. Capsule

The thin **capsule**, situated deep to the tonsil, provides **septa** for the tonsil.

4. Glands

Ducts of the **seromucous glands**, beneath the capsule, pierce the tonsil to open onto the epithelially covered surface.

C. Lingual Tonsils

1. Epithelium

Stratified squamous nonkeratinized epithelium covers the tonsil and extends into the shallow **crypts**.

2. Lymphatic Nodules (Lymphoid Nodules)

Most **lymphatic nodules** present **germinal centers**.

3. Capsule

The **capsule** is thin and ill defined.

4. Glands

Seromucous glands open into the base of **crypts**.

III. SPLEEN

A. Capsule

The **capsule**, composed predominantly of **dense irregular collagenous connective tissue**, is significantly thickened at the **hilum**. The capsule also possesses a small amount of **elastic fibers** and some **smooth muscle cells**. It is covered by **mesothelium** (simple squamous epithelium) but is not surrounded by adipose tissue. **Trabeculae**, bearing blood vessels, extend from the capsule into the substance of the spleen.

B. White Pulp

White pulp is composed of **periarterial lymphatic sheaths** and **lymphatic nodules** with germinal centers (Lymphoid Nodules). Both periarterial lymphatic sheaths (predominantly **T lymphocytes**) and lymphatic nodules (predominantly **B lymphocytes**) surround the eccentrically located **central artery**.

C. Marginal Zone

A looser accumulation of **lymphocytes**, **macrophages**, and **plasma cells** are located between white and red pulps. The vascular supply of this zone is provided by **capillary loops** derived from the **central artery**.

D. Red Pulp

Red pulp is composed of **pulp cords** and **sinusoids**. Pulp cords are composed of delicate reticular fibers, stellate-shaped **reticular cells**, **plasma cells**, **macrophages**, and **cells** of the **circulating blood**. **Sinusoids** are lined by elongated discontinuous **endothelial cells** surrounded by thickened hoop-like **basement membrane** in association with **reticular fibers**. The various regions of **penicilli** are evident in the red pulp. These are **pulp arterioles**, **sheathed arterioles**, and **terminal arterial capillaries**. Convincing evidence to determine whether circulation in the red pulp is open or closed is not available, although, in humans, the open circulation is believed to be the most prevalent.

E. Reticular Fibers

With the use of special stains, an extensive network of **reticular fibers**, which constitute the framework of the spleen, can be demonstrated.

IV. THYMUS

A. Capsule

The thin **capsule** is composed of **dense irregular collagenous connective tissue** (with some elastic fibers). **Interlobular trabeculae** extending from the capsule incompletely subdivide the thymus into **lobules**.

B. Cortex

Typically, the **cortex** is devoid of lymphatic nodules or plasma cells. It is composed of lightly staining **epithelial reticular cells**, **macrophages**, and densely packed, darkly staining, small **T lymphocytes** (**thymocytes**) responsible for the dark appearance of the cortex. Epithelial reticular cells also surround **capillaries**, the only blood vessels present in the cortex.

C. Medulla

The lightly staining **medulla** is continuous from lobule to lobule. It is occupied by **plasma cells**, **lymphocytes**, **macrophages**, and **epithelial reticular cells**. Moreover, **thymic** (**Hassall's**) **corpuscles**, concentrically arranged epithelial reticular cells, are characteristic features of the thymic medulla.

D. Involution

The thymus begins to involute subsequent to puberty. The **cortex** becomes less dense because its population of lymphocytes and epithelial reticular cells is, to some extent, replaced by fat. In the medulla, **thymic corpuscles** increase in number and size.

E. Reticular Fibers and Sinusoids

The thymus possesses neither reticular fibers nor sinusoids.

CHAPTER 10

ENDOCRINE SYSTEM

CHAPTER OUTLINE

GRAPHICS

Graphic 10-1 Pituitary Gland and Its Hormones p. 275
Graphic 10-2 Endocrine Glands p. 276
Graphic 10-3 Sympathetic Innervation of the Viscera and the Medulla of the Suprarenal Gland p. 277

TABLES

Table 10-1 Pituitary Gland Hormones p. 268
Table 10-2 Hormones of the Thyroid, Parathyroid, Adrenal, and Pineal Glands p. 270

PLATES

Plate 10-1 Pituitary Gland p. 278
Figure 1 Pituitary gland
Figure 2 Pituitary gland
Figure 3 Pituitary gland
Plate 10-2 Pituitary Gland p. 280
Figure 1 Pituitary gland
Figure 2 Pituitary gland. Pars intermedia. Human
Figure 3 Pituitary gland. Pars nervosa
Figure 4 Pituitary gland. Pars nervosa
Plate 10-3 Thyroid Gland, Parathyroid Gland p. 282
Figure 1 Thyroid gland
Figure 2 Thyroid gland
Figure 3 Thyroid and parathyroid glands
Figure 4 Parathyroid gland
Plate 10-4 Suprarenal Gland p. 284
Figure 1 Suprarenal gland
Figure 2 Suprarenal gland
Figure 3 Suprarenal gland
Figure 4 Suprarenal gland
Plate 10-5 Suprarenal Gland, Pineal Body p. 286
Figure 1 Suprarenal gland. Cortex
Figure 2 Suprarenal gland. Medulla
Figure 3 Pineal body. Human
Figure 4 Pineal body. Human
Plate 10-6 Pituitary Gland, Electron Microscopy (EM) p. 288
Figure 1 Pituitary gland. Pars anterior (EM)
Plate 10-7 Pituitary Gland, Electron Microscopy (EM) p. 289
Figure 1 Pituitary gland (EM)

Review Plate 10-1 p. 290

Figure 1 Pituitary gland. Pars anterior. Human. Paraffin section. Masson stain
Figure 2 Pituitary gland. Pars nervosa. Human. Paraffin section. Masson stain
Figure 3 Thyroid gland. Human. Paraffin section
Figure 4 Thyroid gland. Human. Paraffin section

Review Plate 10-2 p. 292

Figure 1 Parathyroid gland. Human. Paraffin section
Figure 2 Suprarenal gland. Cortex. Human. Paraffin section
Figure 3 Suprarenal gland. Medulla. Human. Paraffin section
Figure 4 Pineal gland. Human. Paraffin section

The endocrine system, in cooperation with the nervous system, orchestrates homeostasis by influencing, coordinating, and integrating the physiological functions of the body. It consists of several glands, isolated groups of cells within certain organs, and individual cells scattered among parenchymal cells of the body. This chapter considers only that part of the endocrine system that is composed of glands; islets of Langerhans, interstitial cells of Leydig, cells responsible for ovarian hormone production, and DNES (diffuse neuroendocrine) cells are treated in more appropriate chapters.

The **endocrine glands** to be discussed here are the

- pituitary,
- thyroid,
- parathyroid,
- suprarenal glands, and
- pineal body.

All of these glands produce **hormones**, low-molecular-weight molecules, that they secrete into the connective tissue spaces.

- If these hormones act on the same cells that produces them, then they are called **autocrine hormones**.
- If these hormones act on target cells in their immediate vicinity, then they are known as **paracrine hormones**.
- If these hormones enter blood vessels to be transported to their target cells, then they are referred to as **endocrine hormones** (identified as just **hormones** in this chapter).

The current chapter details hormones (see Tables 10-1 and 10-2), whereas other chapters (nervous tissue, respiratory system, and digestive system) discuss autocrine and paracrine hormones. The endocrine glands that manufacture or store hormones possess an extensive vascular supply that is particularly rich in **fenestrated capillaries**.

Pituitary Gland

Since the pituitary gland develops from two separate embryonic origins, the epithelium of the pharyngeal roof, and the floor of the diencephalon, it is frequently discussed as being subdivided into two parts:

- the **adenohypophysis** (**pars anterior**, **pars tuberalis**, and **pars**

intermedia) and the

- **neurohypophysis** (**pars nervosa** and **infundibular stalk**).
  - The neurohypophysis is continuous with the **median eminence** of the hypothalamus via the thin neural **infundibular stalk** (see Table 10-1 and Graphic 10-1). It is through the infundibular stalk that axons of cell bodies located in the **paraventricular** and **supraoptic nuclei** of the **hypothalamus** reach and terminate in the **pars nervosa**.

Table 10-1 Pituitary Gland Hormones

Region	Hormone Produced or Stored	Releasing Hormone	Inhibiting Hormone	Principal Functions
Pars distalis	Somatotropin (growth hormone [GH])	SRH	Somatostatin	Generally increases cellular metabolism; stimulates liver to release insulin-like growth factors I and II resulting in cartilage proliferation and long bone growth
	Prolactin	PRH	PIF	Stimulates mammary gland development during pregnancy and production of milk after parturition
	Adrenocorticotropic hormone (ACTH, corticotropin)	CRH		Induces the zona fasciculata to synthesize and secrete cortisol and corticosterone and cells of the zona reticularis to synthesize and release an drogens
	Follicle-stimulating hormone (FSH)	GnRH and leptin	Inhibin (in males)	Promotes secondary and graafian follicle development as well as estrogen secretion in females; stimulates sertoli cells to produce androgen-binding protein in males
	Luteinizing hormone (LH) in females	GnRH		Promotes ovulation, corpus luteum formation, secretion of estrogen and progesterone in females
	Luteinizing hormone (LH) in males			Promotes secretion of testosterone by Leydig cells in men
	TSH (thyrotropin)	TRH		Stimulates secretion and release of triiodothyronine and thyroxine by thyroid follicular cells
Pars nervosa	Oxytocin			Stimulates uterine smooth muscle contraction during parturition. Stimulates contractions of mammary gland myoepithelial cells during suckling
	Vasopressin (antidiuretic hormone [ADH])			Elevates blood pressure by inducing vascular smooth muscle contraction; causes water resorption in collecting tubules of the kidney

CRH, corticotropin-releasing hormone; GnRH, gonadotropin-releasing hormone; PIH, prolactin-inhibiting hormone; PRH, prolaction-releasing hormone; SRH, somatotropin-releasing hormone; TRH, thyrotropin-releasing hormone.

The pituitary gland receives its **blood supply** from the right and left **superior hypophyseal arteries**, serving the median eminence, pars tuberalis, and the infundibulum, demonstrating that there is not only a neural but also a vascular connection between the median eminence and the pituitary gland. Additionally, branches from the right and left **inferior hypophyseal arteries** provide blood supply to the pars nervosa.

The two superior hypophyseal arteries give rise to the

- **primary capillary plexus** located in the region of the median eminence; these capillaries receive **releasing hormones** produced by the neurons of the median eminence nuclei.
- **Hypophyseal portal veins** drain the primary capillary plexus and deliver the blood containing these releasing hormones into the **secondary capillary plexus**.
- Both capillary plexuses are composed of fenestrated capillaries.

The secondary capillary plexus is located in the pars anterior, where these releasing hormones control the activities of the parenchymal cells. It should be noted that blood also flows in the opposing direction, that is, from the pituitary into the median eminence, thereby ensuring that communication occurs seamlessly in both directions. Moreover, the hypothalamus receives information from the entire body as well as from other regions of the brain, permitting it to perform its function in regulating homeostasis.

Pars Anterior (Pars Distalis)

The **pars anterior** (**pars distalis**) is composed of numerous parenchymal cells arranged in thick cords, with large capillaries of the secondary capillary plexus, known as **sinusoids**, richly vascularizing the intervening regions. The parenchymal cells are classified into two main categories: those whose granules readily take up stain, chromophils, and those cells that do not possess a strong affinity for stains, chromophobes.

- **Chromophils** are of two types, **acidophils** and **basophils**. Although considerable controversy surrounds the classification of these cells vis-à-vis their function, it is probable that at least six of the seven hormones manufactured by the pars anterior are made by separate cells.
    - Hormones that modulate the secretory functions of the **pituitary-dependent endocrine glands** are **somatotropin**, **thyrotropin** (**TSH**), **follicle-stimulating hormone** (**FSH**), **luteinizing hormone** (**LH**), **prolactin**, **adrenocorticotropin** (**ACTH**), and **melanocyte-stimulating hormone** (**MSH**). It is believed that two types of acidophils produce somatotropin and prolactin, whereas various populations of basophils produce the remaining five hormones (see Table 10-1).
- **Chromophobes**, however, probably do not produce hormones. They are believed to be acidophils and basophils that have released their granules. An additional group of parenchymal cells are the nonsecretory **folliculostellate cells** whose function is not completely understood. The long processes of these cells create gap junctions with each other, a characteristic that implies that they communicate with one another and perhaps aid in the regulation of chromophil function. It is also possible that they act as phagocytes or as regenerative cells to replace defunct acidophils and/or basophils.

Control of Anterior Pituitary Hormone Release

The axons whose cell bodies are located in the paraventricular and arcuate nuclei of the hypothalamus terminate at the primary capillary bed.

- These axons store *releasing hormones* (**somatotropin-releasing hormone**, **prolactin-releasing hormone**, **corticotropin-releasing hormone**, **thyrotropin-releasing hormone**, and **luteineizing hormone-releasing hormone**) and *inhibitory hormones* (**prolacting inhibiting hormone**, **inhibin**, and **somatostatin**).
- The hormones are released by these axons into the primary capillary plexus and are conveyed to the secondary capillary plexus by the hypophyseal portal veins.
- The hormones then activate (or inhibit) the **basophils** and **acidophils** of the pars anterior, causing them to release or prevent them from releasing their hormones.

An additional control is the mechanism of negative feedback, so that the presence of specific plasma levels of the pituitary hormones prevents the chromophils from releasing additional quantities of their hormones.

Pars Intermedia

The **pars intermedia** is not well developed in humans. It is believed that the basophil cell population of this region produce **proopiomelanocortin**. This large protein is cleaved within the basophil into **lipotropic hormone** (**LPH**) and **adrenocorticotropic hormone** (**ACTH**). Other enzymes within these cells can convert ACTH into **melanotropic hormone** (**MSH**) and LPH into β-**endorphin**.

Pars Tuberalis

The pars tuberalis forms a partial coat around the infundibular stalk. It may house basophils that may manufacture both luteinizing hormone and follicle-stimulating hormone.

Pars Nervosa and Infundibular Stalk

- The **pars nervosa** does not present a very organized appearance. It is composed of **pituicytes**, cells believed to be neuroglial in nature that may fulfill a supporting function for the numerous unmyelinated axons of the pars nervosa.

- These axons, whose cell bodies are located in the **supraoptic** and **paraventricular nuclei** of the hypothalamus, enter the pars nervosa by the formation of the **hypothalamo-hypophyseal tract**.
- They possess expanded axon terminals, referred to as **Herring bodies**, within the pars nervosa.
    - Herring bodies contain **oxytocin** and **antidiuretic hormone** (**ADH, vasopressin**), two neurosecretory hormones that are stored in the pars nervosa but are manufactured in the cell bodies in the **hypothalamus**.
    - *Oxytocin* is a powerful smooth muscle constrictor that affects the muscular wall of the uterus during parturition (birth process) and also the myoepthelial cells of the mammary glands to eject milk as the baby is feeding. *Antidiuretic hormone* prompts the cells of the kidney collecting tubule to conserve water and concentrate the urine.
    - The release of these neurosecretory hormones (neurosecretions) is mediated by nerve impulses and occurs at the interface between the axon terminals and the fenestrated capillaries. When the axon is ready to *release its secretory products*, the pituicytes withdraw their processes and permit the secretory product a clear access to the capillaries.

Pars Tuberalis

The **pars tuberalis** is composed of numerous cuboidal cells whose function is not known but may house FSH and LH.

Thyroid Gland

The **thyroid gland** consists of right and left lobes that are interconnected by a narrow isthmus across the thyroid cartilage and upper trachea (see Table 10-2 and Graphic 10-2). It is enveloped by a connective tissue capsule whose septa penetrate the substance of the gland, forming not only its supporting framework but also a conduit for its rich vascular supply.

Table 10-2 Hormones of the Thyroid, Parathyroid, Adrenal, and Pineal Glands

Gland	Hormone	Stimulating Hormone	Principal Functions
Thyroid gland	Thyroxine (T_4) and triiodothyronine (T_3)	Thyroid-stimulating hormone (TSH)	Promotes gene transcription and stimulates carbohydrate and fat metabolism. Increases basal metabolism, growth rates, endocrine gland secretion, heart rate, and respiration. Decreases cholesterol, phospholipid, and triglyceride levels, and lowers body weight
	Calcitonin (thyrocalcitonin)		Lowers blood calcium levels by suppressing osteoclastic activity
Parathyroid gland	Parathyroid hormone (PTH)		Increases blood calcium levels
Suprarenal (adrenal) gland			
Cortex			
Zona glomerulosa	Mineralcorticoids (aldosterone and deoxycorticosterone)	Angiotensin II and ACTH	Stimulates distal convoluted tubules of the kidney to resorb sodium and excrete potassium
Zona fasciculata	Glucocorticoids (cortisol and corticosterone)	ACTH	Controls carbohydrate, lipid, and protein metabolism. Stimulates gluconeogenesis. Reduces inflamation and supresses the immune system
Zona reticularis	Androgens (dehydroepiandrosterone and androstenedione)	ACTH	No significant effect in a healthy individual
Medulla	Catecholamines (epinephrine and norepinephrine)	Preganglionic sympathetic and splanchnic nerves	Epinephrine—increases blood pressure and heart rate; promotes glucose release by the liver Norepinephrine—elevates blood pressure via vasoconstriction
Pineal body (pineal gland)	Melatonin	Norepinephrine	Influences the individual's diurnal rhythm and inhibits FSH release thus regulating the reproductive cycle in animals that reproduce only at a specific time of the year

The parenchymal cells of the gland are arranged in numerous follicles, composed of a **simple cuboidal epithelium** lining a central **colloid-filled lumen**. The colloid, secreted and resorbed by the **follicular cells**, is composed of the thyroid hormone that is bound to a large protein, and the complex is known as **thyroglobulin**. An additional secretory cell type, **parafollicular cells** (**clear cells**), a member of the **DNES** family of cells, is present in the thyroid. These cells have no contact with the colloidal material. They manufacture the hormone **calcitonin**, which is released directly into the connective tissue in the immediate vicinity of capillaries. Thyroid hormone is essential for regulating basal metabolism and for influencing growth rate and mental processes and generally stimulates endocrine gland functioning. Calcitonin helps to decrease calcium concentrations in the blood by inhibiting bone resorption by osteoclasts (i.e., when blood calcium levels are high, calcitonin is released).

Parathyroid Glands

The **parathyroid glands**, usually four in number, are embedded in the fascial sheath of the posterior aspect of the thyroid gland. They possess slender connective tissue capsules from which septa are derived to penetrate the glands and convey a vascular supply to the interior. In the adult, two types of parenchymal cells are present in the parathyroid glands: numerous small **chief cells** and a smaller number of large **acidophilic cells**, the **oxyphils**. Fatty infiltration of the glands is common in older individuals. Although there is no known function of oxyphils, some suggest that they may be a nonsecretory phase of the chief cells.

Chief cells produce **parathyroid hormone** (**PTH**), the most important, "minute-to-minute," regulator of calcium in the body. If the blood calcium levels drop below normal, G protein binds calcium-sensing receptors on the chief cells, known as **transmembrane calcium receptors** (**CaSR**). If there is enough Ca^{2+} present in the blood, then the CaSR has calcium complexed with it and the cell is inhibited from releasing PTH. If the blood calcium level is below normal, then calcium ions are not available to bind to CaSR, and it activates the G proteins to cause these cells to release PTH. Parathyroid hormone helps control serum calcium levels by (1) acting directly on osteoblasts prompting them to increase osteoclastic activity, (2) reducing calcium loss through the kidneys, and (3) promoting the production of vitamin D (**calcitriol**) by the proximal tubule cells of the kidneys because calcitriol is essential for calcium absorption in the intestines.

Suprarenal Glands

The **suprarenal glands** (adrenal glands in some animals) are invested by a connective tissue capsule (see Graphics 10-2 and 10-3). The glands are derived from two different embryonic origins, namely, **mesodermal epithelium**, which gives rise to the **cortex**, and **neuroectoderm**, from which the **medulla** originates. The rich vascular supply of the gland is conveyed to the interior in connective tissue elements derived from the capsule.

Cortex

The **cortex** is subdivided into three concentric regions or zones that secrete specific hormones (see Table 10-2). Control of these hormonal secretions is

mostly regulated by ACTH from the pituitary gland.

- The outermost region, just beneath the capsule, is the **zona glomerulosa**, where the cells are arranged in arches and spherical clusters with numerous capillaries surrounding them.
    - Cells of the zona glomerulosa secrete **aldosterone**, a mineralocorticoid that acts on cells of the distal convoluted tubules of the kidney to modulate water and electrolyte balance.
- The second region, the **zona fasciculata**, is the most extensive. Its parenchymal cells, usually known as **spongiocytes**, are arranged in long cords, with numerous capillaries between the cords.
- Zona fasciculata cells secrete **cortisol** and **corticosterone**.
    - These glucocorticoids regulate carbohydrate metabolism, facilitate the catabolism of fats and proteins, exhibit anti-inflammatory activity, and suppress the immune response.
- The innermost region of the cortex, the **zona reticularis**, is arranged in anastomosing cords of cells with a rich intervening capillary network.
    - Zona reticularis cells secrete weak **androgens** that promote masculine characteristics. At the junction of the zona fasciculata with the zona glomerulosa, there are regenerative cells, known as **progenitor cells**, that can enter the cell cycle to form new cells to replace defunct parenchymal cells of the suprarenal cortex.

Medulla

Parenchymal cells of the **medulla**, derived from neural crest material, are disposed in irregularly arranged short cords surrounded by capillary networks. They contain numerous granules that stain intensely when the freshly cut tissue is exposed to chromium salts. This is referred to as the chromaffin reaction, and the cells are called **chromaffin cells**. There are two populations of **chromaffin cells** that secrete the two hormones (see Table 10-2) of the suprarenal medulla, mainly:

- **epinephrine** (adrenaline) or
- **norepinephrine** (noradrenaline).

Secretion of these two catecholamines is directly regulated by preganglionic fibers of the sympathetic nervous system that impinge on the postganglionic

sympathetic neuron-like chromaffin cells, which are considered to be related to postganglionic sympathetic neurons (see Graphic 10-3). Catecholamine release occurs in physical and psychological stress. Moreover, scattered, large **postganglionic sympathetic ganglion cells** in the medulla act on smooth muscle cells of the medullary veins, thus controlling blood flow in the cortex.

Pineal Body

The **pineal body** (**epiphysis**) is a projection of the roof of the diencephalon (see Graphic 10-2). The connective tissue covering of the pineal body is pia mater, which sends trabeculae and septa into the substance of the pineal body, subdividing it into incomplete lobules. Blood vessels along with postganglionic sympathetic nerve fibers from the superior cervical ganglia, travel, in these connective tissue elements. As the nerve fibers enter the pineal body they lose their myelin sheath. The parenchyma of the pineal body is composed of **pinealocytes** and **neuroglial cells**.

- The pinealocytes form communicating junctions with each other and manufacture, and immediately release, **melatonin** with the assistance of the rate-limiting enzyme **arylalkylamine *N*-acetyltransferase** (**AANAT**).
- Neuroglial cells do not appear to have any secretory functions, but they lend support to pinealocytes.
- Interestingly melatonin is manufactured only at night because the activity of AANAT is repressed in daylight. The pineal body receives indirect input from special **ganglion cells** of the **retina**, which allows the pineal to differentiate between day and night and, in that manner, assists in the establishment of the circadian rhythm. Melatonin is used in some instances to treat jet lag and in regulating emotional responses related to shortened daylight during winter, a condition called seasonal affective disorder (SAD).
- The intercellular spaces of the pineal body contain calcified granular material known as **brain sand** (**corpora arenacea**), whose significance, if any, is not known.

Histophysiology

I. MECHANISM OF HORMONAL ACTION

Hormones may be classified according to various criteria including whether they are lipid insoluble, such as proteins, polypeptide hormones, or those derived from amino acids; or lipid soluble, such as those derived from fatty acids or steroids. No matter the type of hormones that one examines, they all are released by specific cells, the **releasing cells** and are designed for their particular destination, the **target cells**. Since the hormones discussed in this chapter travel through the blood stream they can come in contact with a plethora of cells, but they affect only those cells that possess **receptor molecules** designed for a particular hormone. These receptor molecules may be embedded on the target cell plasma membrane (**cell-surface receptors**), they may be in the cytosol (**intracytoplasmic receptors**), or they may be within the nucleus (**intranuclear receptors**) of the target cell. When the hormone binds to its receptor the target cell responds either by actively performing a specific task or by becoming inhibited from performing a particular task. Hormones that bind to a receptor inside the nucleus or a hormone-receptor complex formed in the cytosol enters the nucleus attach to the DNA of the cell and cause its **transcription**.

Hormones that bind to **cell-surface receptors**, **catalytic receptors**, or to **G protein complexes** cause the intracytoplasmic moiety of the receptor to initiate the activation of **regulatory molecules/ions**, such a **cAMP**, **cGMP**, members of the **inositol family**, or the release of **calcium ions**. These regulatory molecules/ions are known as second messengers. It is these second messengers that induce the required response by the target cell.

Hormones, based on their chemical nature, are of three types, nonsteroid, steroid based, and amino acid derivatives. **Nonsteroid-based hormones** (**proteins and polypeptides**) are small peptides (ADH and oxytocin) or small proteins (glucagon, insulin, anterior pituitary proteins, and parathormone). **Amino acid derivatives** include insulin, norepinephrine, and thyroid hormone. **Steroid-based hormones and those of fatty acid derivates** are cholesterol derivatives (aldosterone, cortisol, estrogen, progesterone, and testosterone). Because of the specificity of the reaction, only a minute quantity of the hormone is required.

A. Nonsteroid-Based Hormones and Amino Acid Derivatives

Nonsteroid-based endocrine hormones and amino acid derivatives bind to

receptors (some are G protein linked, and some are catalytic) located on the target cell membrane, activate them, and thus initiate a sequence of intracellular reactions. These may act by altering the state of an **ion channel** (opening or closing) or by activating (or inhibiting) an **enzyme** or group of enzymes associated with the cytoplasmic aspect of the cell membrane.

Opening or closing an ion channel will permit the particular ion to traverse or inhibit the particular ion from traversing the cell membrane, thus altering the membrane potential. Neurotransmitters and **catecholamines** act on ion channels. The binding of most hormones to their receptor will have only a single effect, which is the activation of **adenylate cyclase**. This enzyme functions in the transformation of ATP to **cAMP** (**cyclic adenosine monophosphate**), the major **second messenger** of the cell. cAMP then activates a specific sequence of enzymes that are necessary to accomplish the desired result. There are a few hormones that activate a similar compound, **cyclic guanosine monophosphate** (**cGMP**), which functions in a comparable fashion. Some hormones facilitate the opening of **calcium channels**; calcium enters the cell, and three or four calcium ions bind to the protein **calmodulin**, altering its conformation. The altered calmodulin is a **second messenger** that activates a sequence of enzymes, causing a specific response.

B. Steroid-Based Hormones

Steroid-based endocrine hormones diffuse into the target cell through the plasma membrane and, once inside the cell, bind to a **receptor molecule**. The receptor molecule-hormone complex enters the nucleus, seeks out a specific region of the DNA molecule, and initiates the synthesis of mRNA. The newly formed mRNA codes for the formation of specific enzymes that will accomplish the desired result. The presence of most hormones also elicits a vascularly mediated negative feedback response, in that subsequent to a desired response, the further production and/or release of that particular hormone is inhibited.

II. THYROID HORMONE

Thyroid hormones are unusual among the amino acid derivative and nonsteroid-based hormones, in that they directly enter the nucleus, where they bind with **receptor molecules**. The hormone-receptor complexes control the activities of **operators** and/or **promoters**, resulting in mRNA transcription. The newly formed mRNAs enter the cytoplasm, where they are translated into

proteins that elevate the cell's metabolic activity.

A. Synthesis of Thyroid Hormone

The process of thyroid hormone synthesis relies on the availability of **dietary iodine**, which is converted to **iodide** (**I^-**) by cells of the alimentary canal and released into the blood stream. Iodide is preferentially transported into the thyroid follicular cells via sodium/iodide transporters, located at the basal cell membrane, against a concentration gradient (an energy-requiring mechanism). The iodide then leaves the follicular cell at the apical cell membrane via **pendrin**, an iodide/chloride transporter. As the iodide enters the colloid two processes occur at the colloid-cell interphase: **thyroglobulin**, a protein manufactured on the rER and modified and packaged in the Golgi apparatus, also enters the colloid along with **thyroid peroxidase**, an enzyme that oxidizes and thereby activates iodide. Either 1 or 2 activated iodides attach to tyrosine residues of thyroglobulin, forming **monoiodinate tyrosine** (**MIT**) or **diiodinated tyrosine** (**DIT**), respectively. One MIT and one DIT can combine to form a **triiodothyronine** (**T_3**) or two DITs can combine to form a **thyroxine** (**T_4**), and the iodinated thyroglobulin is stored in the colloid. Interestingly, thyroxine concentration in the colloid is almost 10 times greater than the concentration of triiodothyronine.

B. Release of Thyroid Hormone

Thyroid-stimulating hormone (**TSH**) released by the basophils of the anterior pituitary binds to **TSH receptors** on the follicular cell's basal membrane inducing the production and activation of cAMP that, in turn, activates protein kinase A resulting in the release of the thyroid hormones **triiodothyronine** and **thyroxine**. The binding of TSH also induces the follicular cells to increase in height, becoming columnar cells that form finger-like extension, known as **filopodia**, at the colloidal interface. These filopodia encircle small volumes of the colloid, form endocytic vesicles, and transfer them into the cytoplasm. The endocytic vesicle fuse with endosomes, and within these organelles, enzymes liberate the iodinated tyrosines from the thyroglobulins and release them as MITs, DITs, **T_3**s, and **T_4**s. MITs and DITs are deiodinated by the enzyme **iodotyrosine dehalogenase**, and the amino acid and iodine remain in the cytosol as entities that are independent of each other. The thyroid hormones T_3 and T_4 are released into the connective tissue of the thyroid and enter perifollicular

capillary network where they bind to various thyroid hormone carrier proteins to be delivered to their target cells. The hormone is transported into the target cell cytoplasm and from there enters the nucleus to bind to **nuclear thyroid hormone-receptor protein** to trigger transcription of various genes. It should be mentioned that even though the concentration and half-life of T_3 is much less than that of T_4, it is a lot more potent than thyroxine.

CLINICAL CONSIDERATIONS

Pituitary Gland

Galactorrhea is a condition in which a male produces breast milk or a woman who is not breastfeeding produces breast milk. In men, it is often accompanied by impotence, headache, and loss of peripheral vision and in women by hot flashes, vaginal dryness, and an abnormal menstrual cycle. This rather uncommon condition is usually a result of prolactinoma, a tumor of prolactin-producing cells of the pituitary gland. The condition is usually treated by drug intervention or surgery, or both.

Postpartum pituitary infarct is a condition due to the pregnancy-induced enlargening of the pituitary gland and its concommitant increase in its vascularity. The high vascularity of the pituitary increases the chances of a vascular accident, such as hemorrhage, which results in the partial destruction of the pituitary gland. The condition may be severe enough to produce Sheehan's syndrome, which is recognized by the lack of milk production, the loss of pubic and axillary hair, and fatigue.

Pituitary Somatotrope Adenoma

Pituitary somatotrope adenoma is one of the pituitary adenomas, benign tumors, that are more common in adults than in children. Somatotrope adenomas involve proliferation of acidophils that produce an excess of growth hormones, which in children result in **gigantism**, whereas in adults, it results in **acromegaly**. These acidophils grow slowly and usually do not grow outside the sella turcica. Individuals afflicted with untreated acromegaly frequently suffer from complications that increase their chance of succumbing to cardiovascular, cerebrovascular, and respiratory problems. These individuals also present with hypertension.

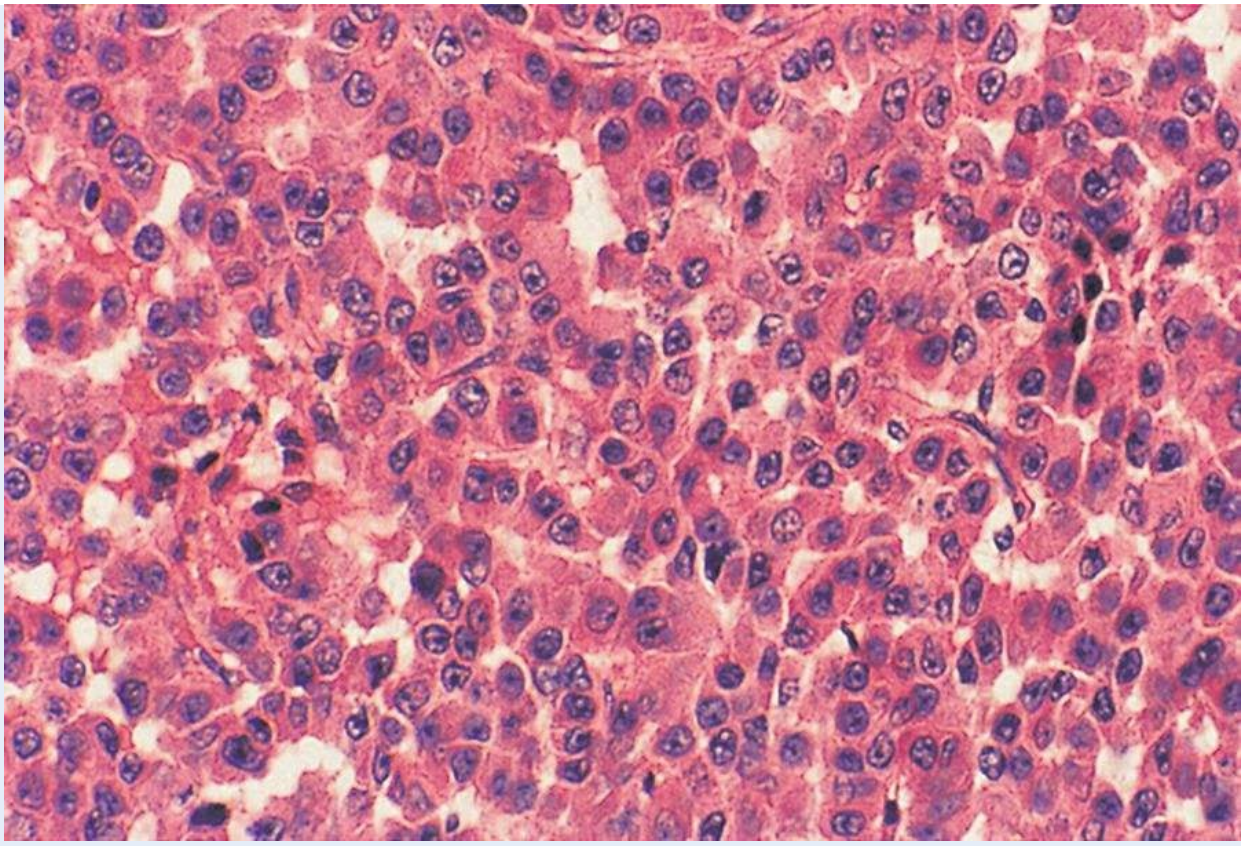

This is a photomicrograph from the pituitary gland of a patient with pituitary somatotrope adenoma. Note that the adenoma cells are arranged in ribbons and cords. (Reprinted from Rubin E, Strayer DS, et al., eds. Rubin's Pathology. Clinicopathologic Foundations of Medicine, 7th ed. Baltimore: Lippincott Williams & Wilkins, 2014. p. 1179, with permission.)

Thyroid Gland

Graves disease is caused by binding of autoimmune IgG antibodies to TSH receptors thus stimulating increased thyroid hormone production (**hyperthyroidism**). Clinically, the thyroid gland becomes enlarged, and there is evidence of exophthalmic goiter (protrusion of the eyeballs).

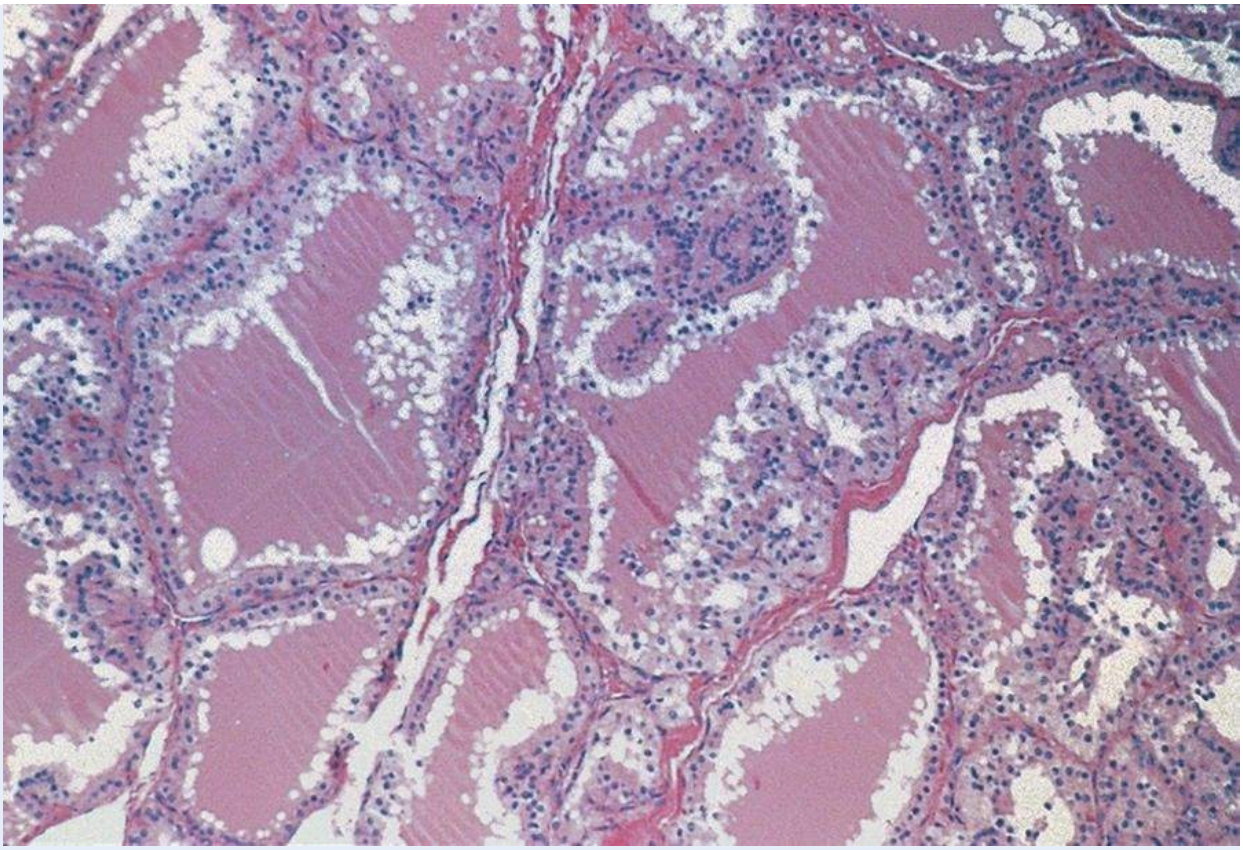

This photomicrograph is from the thyroid gland of a patient with Graves disease. Note that the follicular cells are high columnar hyperplastic cells enclosing pinkish colloid that is scalloped along its periphery. (Reprinted from Rubin E, Strayer DS, et al., eds. Rubin's Pathology. Clinicopathologic Foundations of Medicine, 7th ed. Baltimore: Lippincott Williams & Wilkins, 2014. p. 1187, with permission.)

Parathyroid Gland

Hyperparathyroidism may be due to the presence of a benign tumor causing the excess production of parathyroid hormone. The high levels of circulating PTH cause increased bone resorption with a resultant greatly elevated blood calcium. The excess calcium may become deposited in arterial walls and in the kidneys, creating kidney stones.

Suprarenal Gland

Addison's disease is an autoimmune disease, although it may also be the aftermath of tuberculosis. It is characterized by decreased production of adrenocortical hormones due to the destruction of the suprarenal cortex, and without the administration of steroid treatment, it may have fatal consequences.

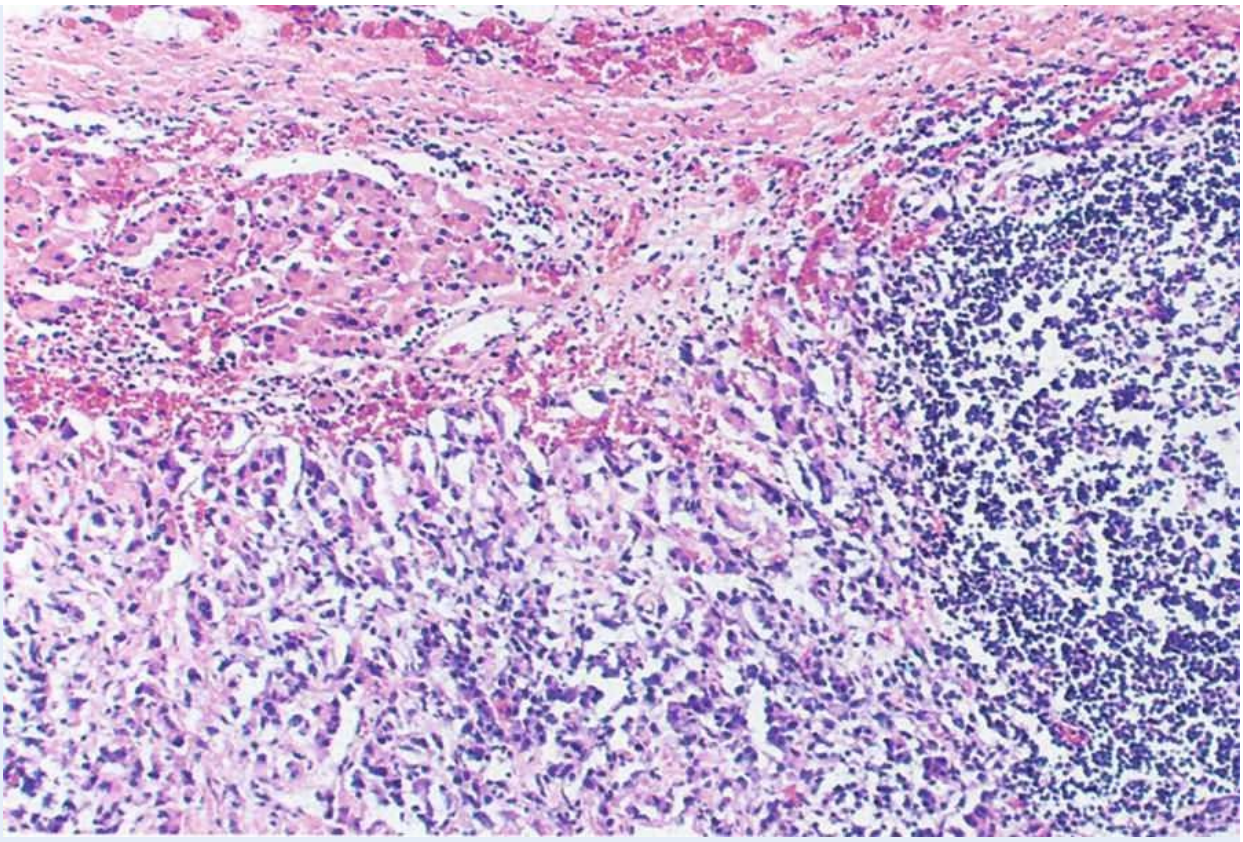

This photomicrograph of the adrenal gland of a patient with Addison' disease displays cortical fibrosis and inflammation as well as a mass of atrophic cortical cells. (Reprinted from Rubin E, Strayer DS, et al., eds. Rubin's Pathology. Clinicopathologic Foundations of Medicine, 7th ed. Baltimore: Lippincott Williams & Wilkins, 2014. p. 1205, with permission.)

Type 2 polyglandular syndrome, a hereditary disorder, affects the thyroid and suprarenal glands in such a fashion that they are underactive (although the thyroid may become overactive). Frequently, patients with this disorder also develop diabetes.

GRAPHIC 10-1 Pituitary Gland and Its Hormones

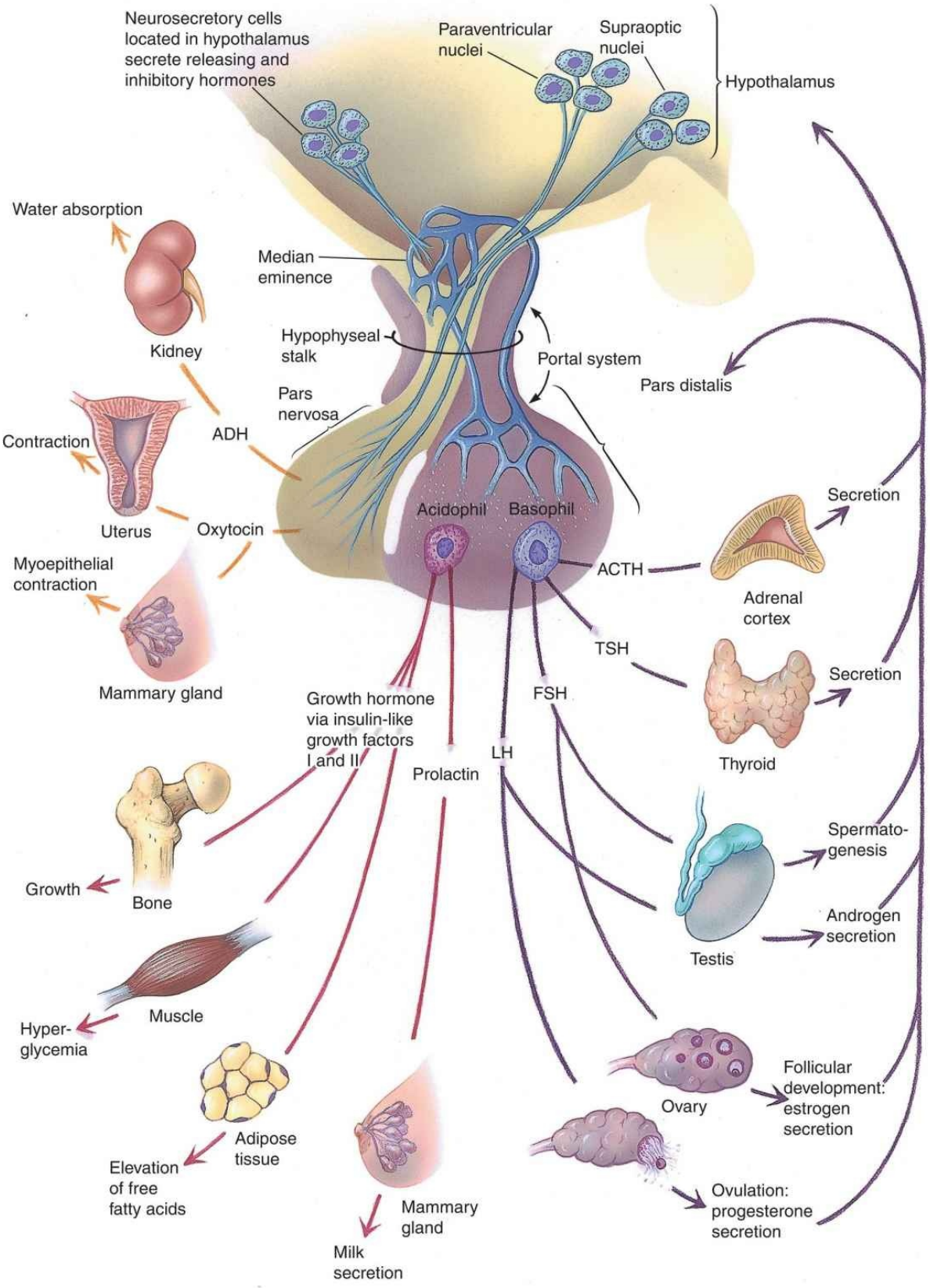
Neurosecretory cells located in hypothalamus secrete releasing and inhibitory hormones
Paraventricular nuclei
Supraoptic nuclei
Hypothalamus
Water absorption
Kidney
Median eminence
Hypophyseal stalk
Portal system
Pars distalis
Pars nervosa
ADH
Contraction
Uterus
Oxytocin
Acidophil
Basophil
Secretion
ACTH
Adrenal cortex
Myoepithelial contraction
Mammary gland
TSH
Secretion
Thyroid
Growth hormone via insulin-like growth factors I and II
FSH
LH
Prolactin
Spermato-genesis
Androgen secretion
Testis
Growth
Bone
Muscle
Hyper-glycemia
Follicular development: estrogen secretion
Ovary
Adipose tissue
Elevation of free fatty acids
Ovulation: progesterone secretion
Mammary gland
Milk secretion

GRAPHIC 10-2 Endocrine Glands

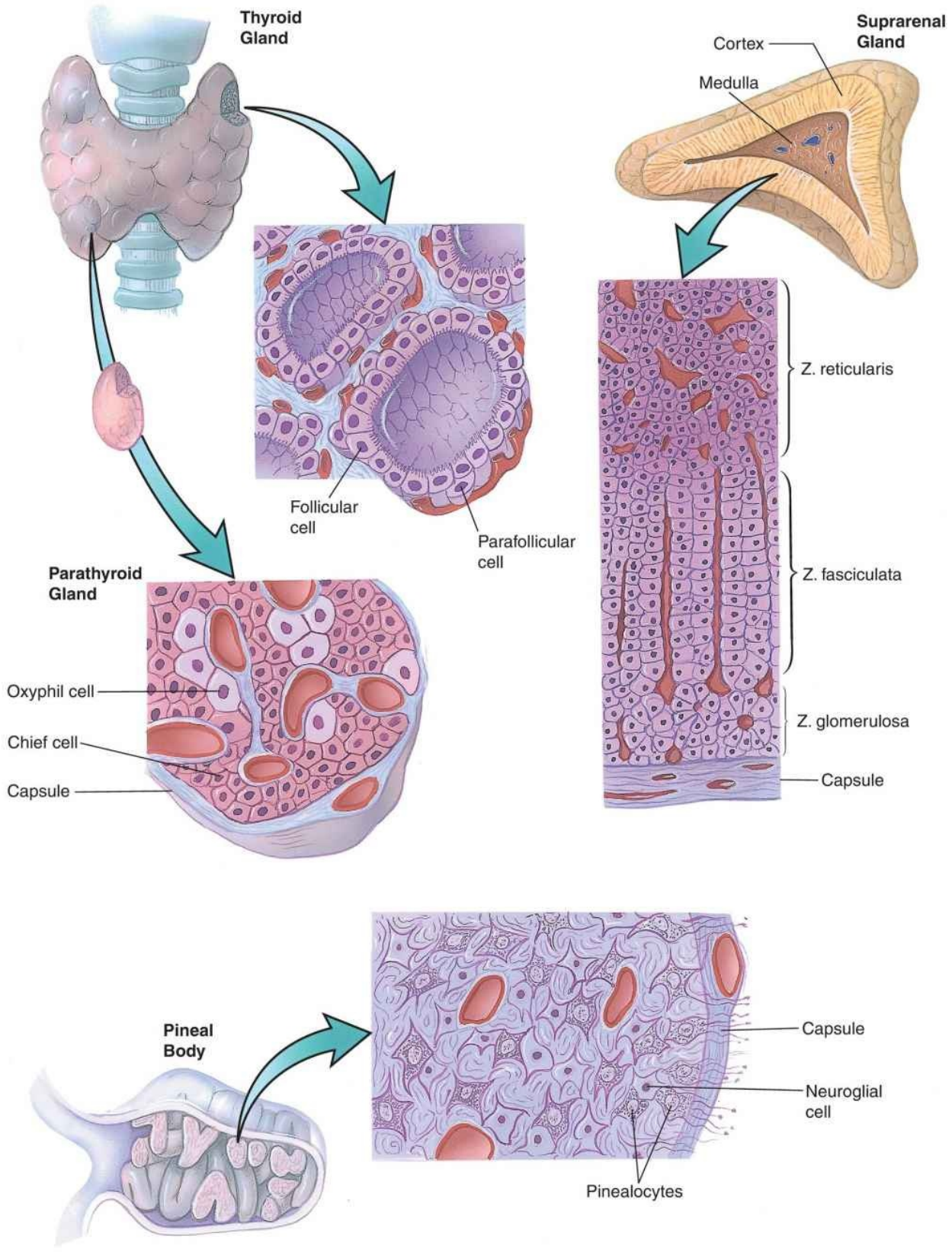
Thyroid Gland
Follicular cell
Parafollicular cell
Parathyroid Gland
Oxyphil cell
Chief cell
Capsule
Suprarenal Gland
Cortex
Medulla
Z. reticularis
Z. fasciculata
Z. glomerulosa
Capsule
Pineal Body
Capsule
Neuroglial cell
Pinealocytes

GRAPHIC 10-3 Sympathetic Innervation of the Viscera and the Medulla of the Suprarenal Gland

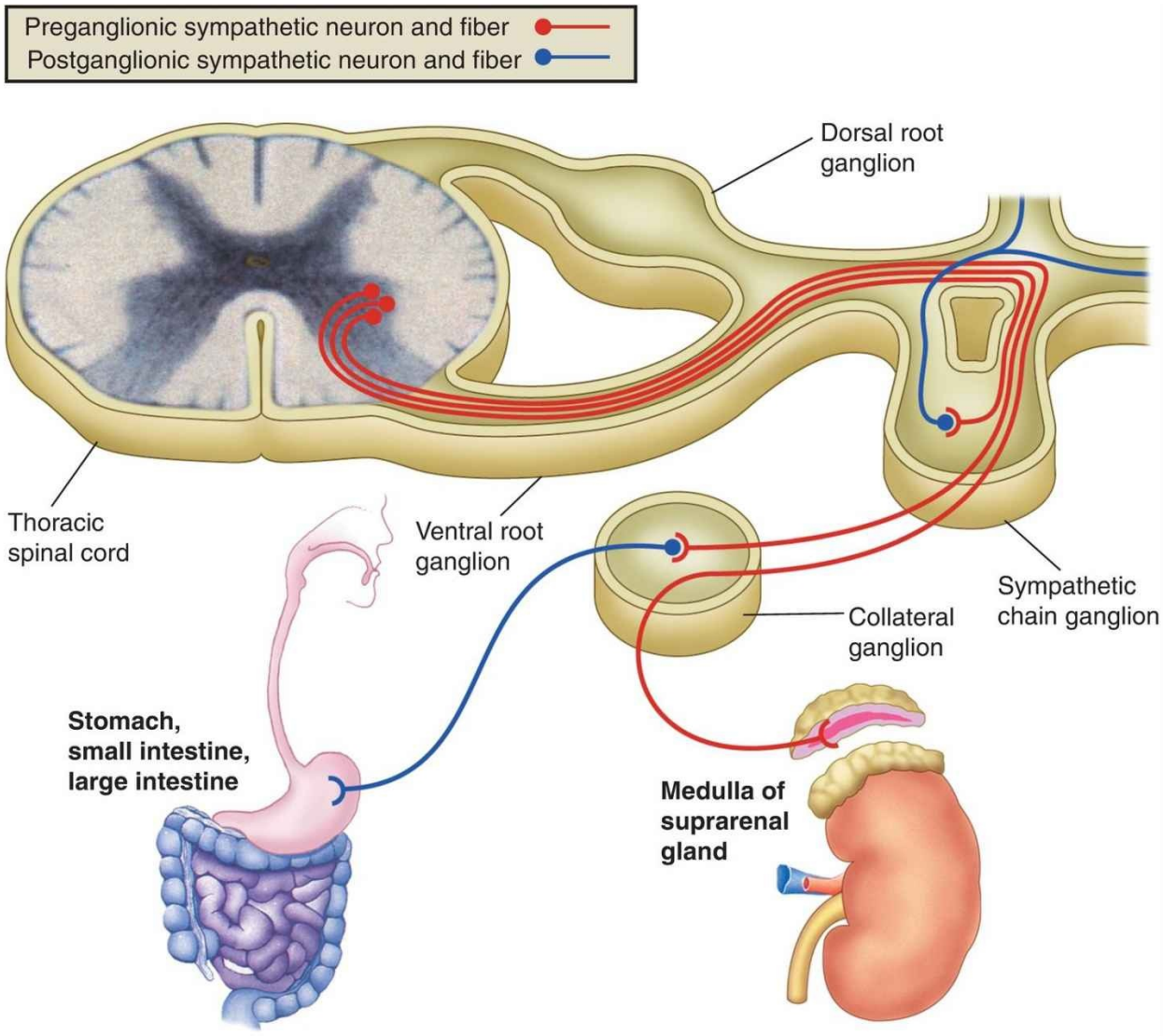

PLATE 10-1 Pituitary Gland

FIGURE 1 Pituitary gland. Paraffin section. ×19.

This survey photomicrograph of the pituitary gland demonstrates the relationship of the gland to the **hypothalamus** (H), from which it is suspended by the infundibulum. The infundibulum is composed of a neural portion, the **infundibular stem** (IS) and the surrounding **pars tuberalis** (PT). Note that the **third ventricle** (3V) of the brain is continuous with the **infundibular recess** (IR). The largest portion of the pituitary is the **pars anterior** (PA), which is

glandular and secretes numerous hormones. The neural component of the pituitary gland is the **pars nervosa** (PN), which does not manufacture its hormones but stores and releases them. Even at this magnification, its resemblance to the brain tissue and to the substance of the infundibular stalk is readily evident. Between the pars anterior and pars nervosa is the **pars intermedia** (PI), which frequently presents an **intraglandular cleft** (IC), a remnant of Rathke's pouch.

FIGURE 2 Pituitary gland. Pars anterior. Paraffin section. ×132.

The pars anterior is composed of large cords of cells that branch and anastomose with each other. These cords are surrounded by an extensive capillary network. However, these capillaries are wide, endothelially lined vessels known as **sinusoids** (S). The parenchymal cells of the anterior pituitary are divided into two groups: **chromophils** (Ci) and **chromophobes** (Co). With hematoxylin and eosin, the distinction between chromophils and chromophobes is obvious. The former stain blue or pink, whereas the latter stain poorly. The *boxed area* is presented at a higher magnification in Figure 3.

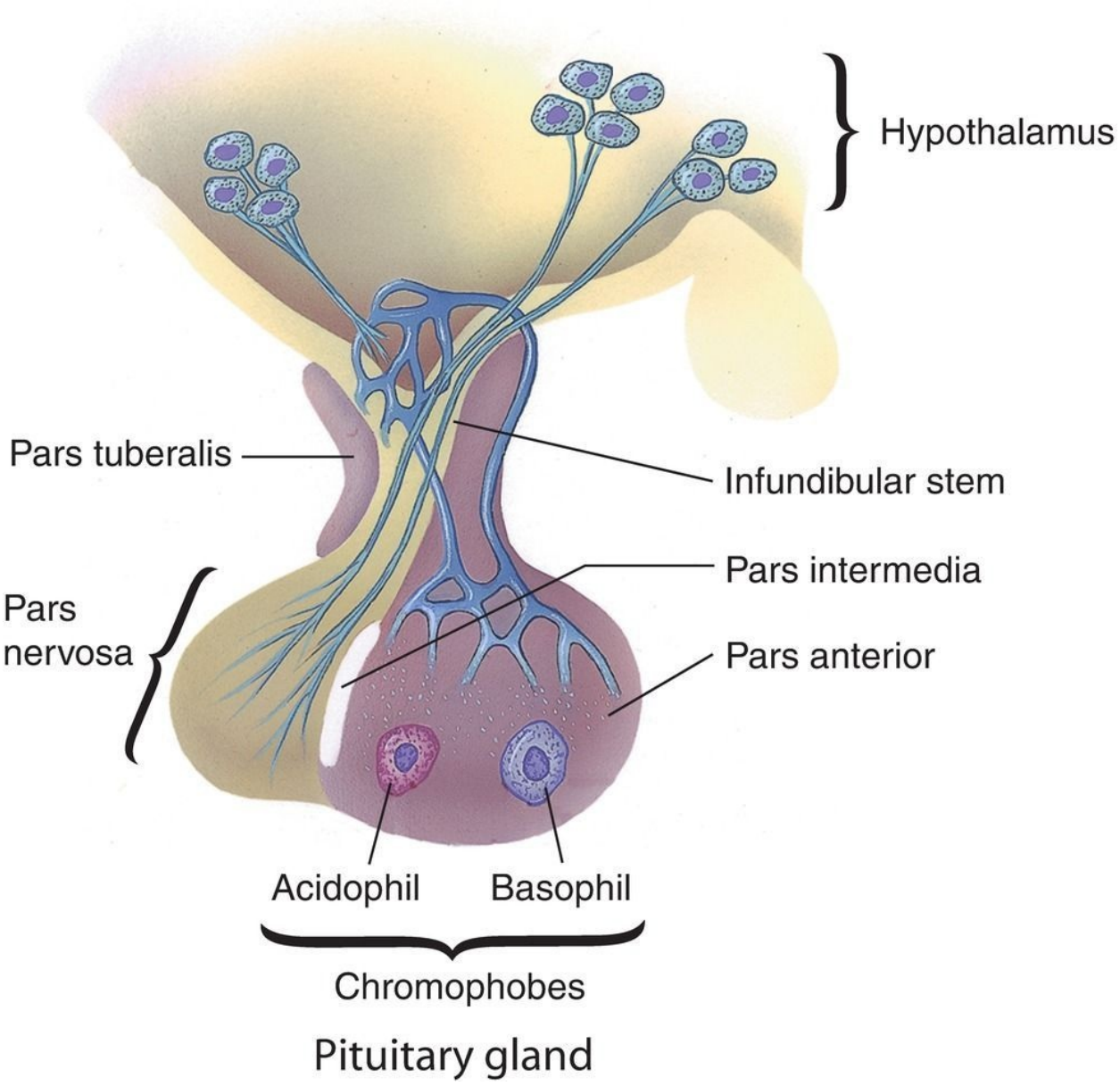

FIGURE 3 Pituitary gland. Pars anterior. Paraffin section. ×270.

This is a higher magnification of the *boxed area* of Figure 2. Note that the **chromophobes** (Co) do not take up the stain well, and only their **nuclei** (N) are demonstrable. These cells are small; therefore, chromophobes are easily recognizable since their nuclei appear to be clumped together. The chromophils may be classified into two categories by their affinity to histologic dyes: blue-staining **basophils** (B) and pink-colored **acidophils** (A). The distinction between these two cell types in sections stained with hematoxylin and eosin is not as

apparent as with some other stains. Note also the presence of a large **sinusoid** (S).

KEY

A	acidophils	**IC**	intraglandular cleft	**PI**	pars intermedia
B	basophils	**IR**	infundibular recess	**PN**	pars nervosa
Ci	chromophils	**IS**	infundibular stem	**PT**	pars tuberalis
Co	chromophobes	**N**	nucleus	**S**	sinusoids
H	hypothalamus	**PA**	pars anterior	**3V**	third ventricle

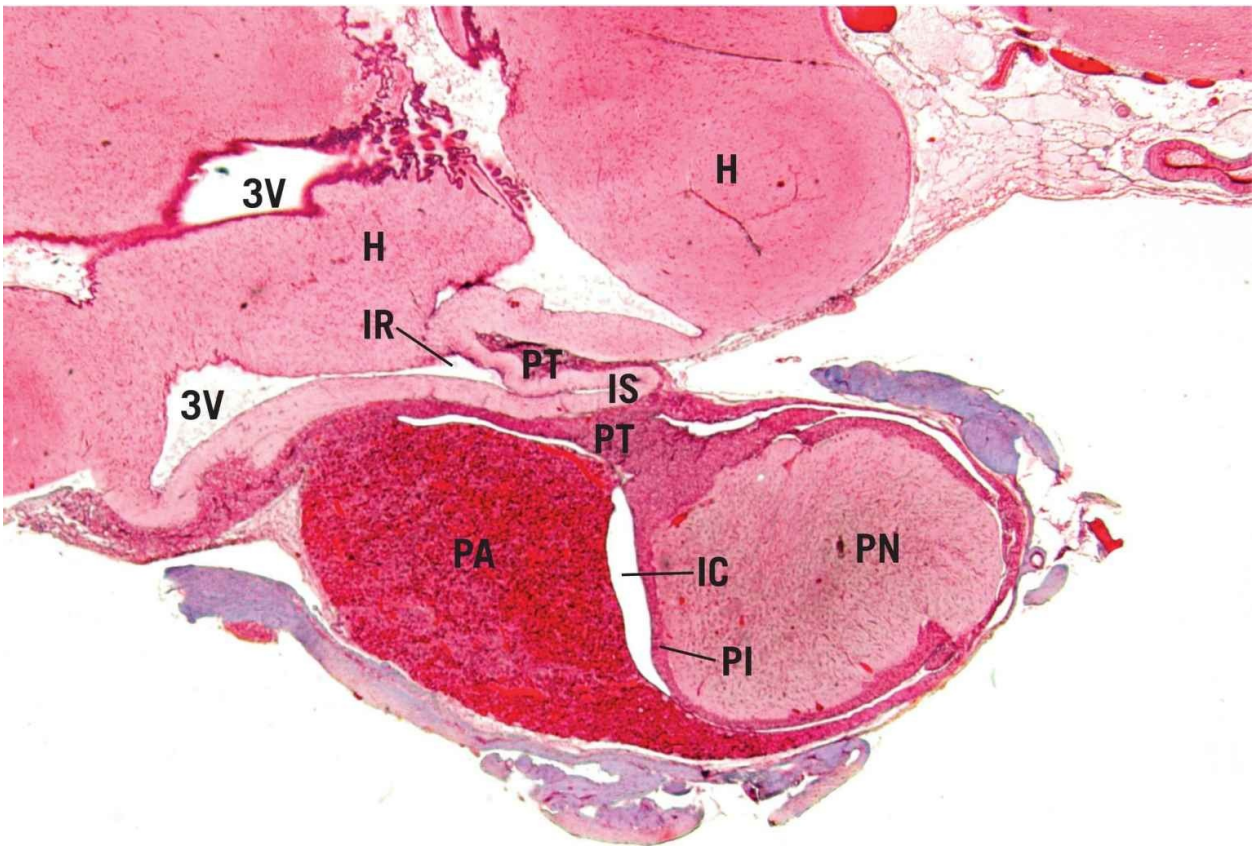

FIGURE 1

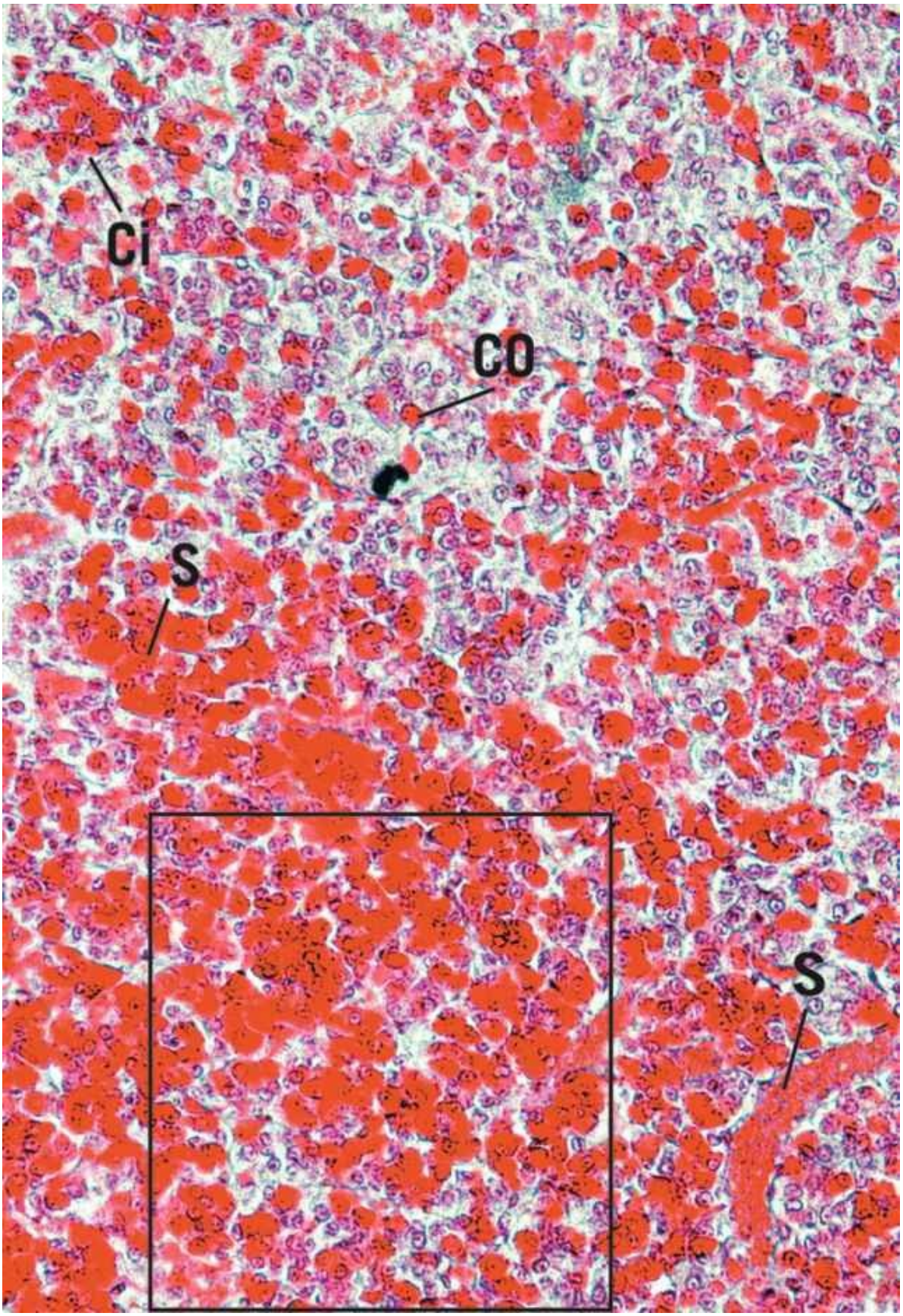
Ci
CO
S
S

FIGURE 2

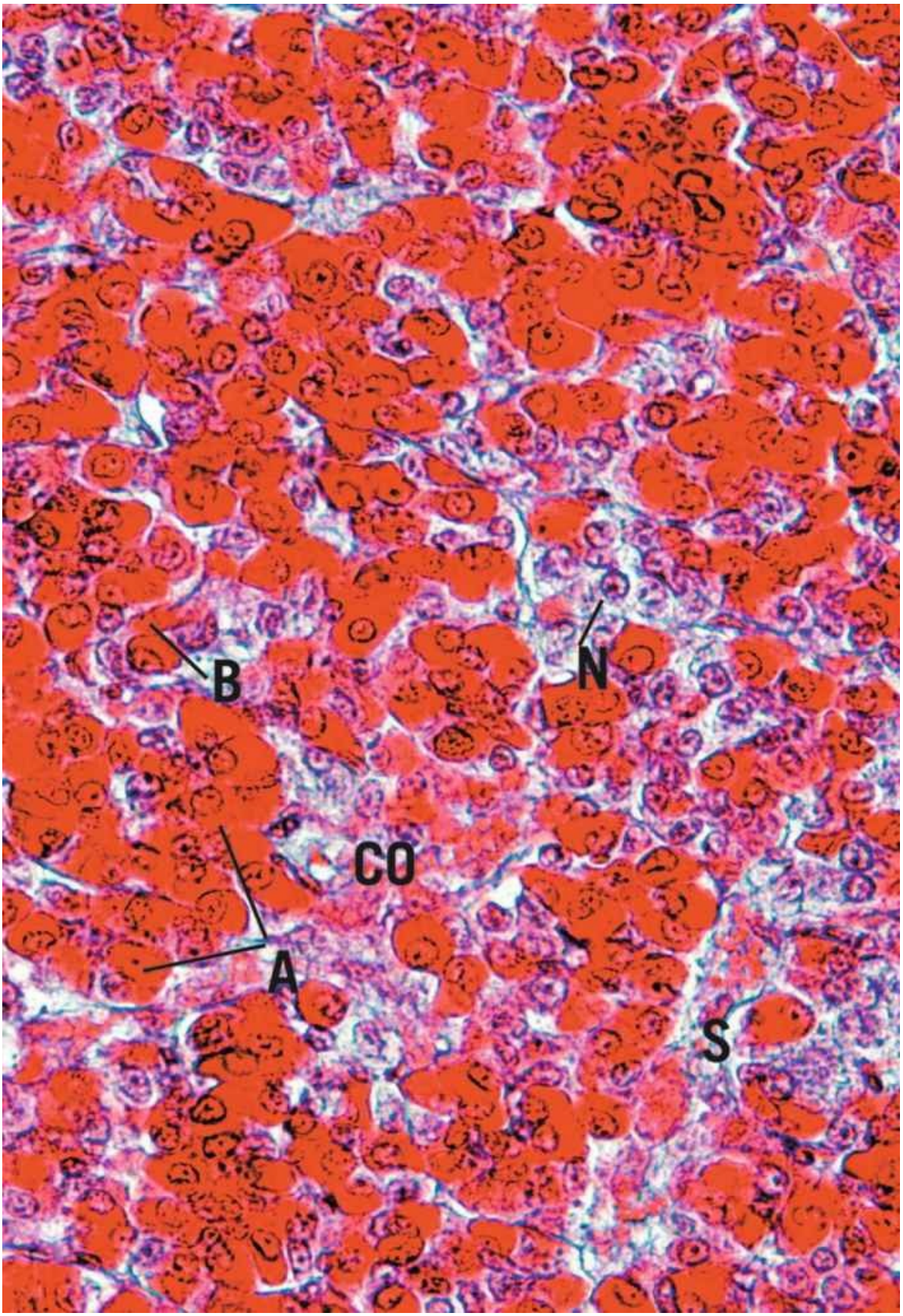
B
N
CO
A
S

FIGURE 3

PLATE 10-2 Pituitary Gland

FIGURE 1 Pituitary gland. Paraffin section. ×540.

It is somewhat difficult to discriminate between the **acidophils** (A) and **basophils** (B) of the pituitary gland stained with hematoxylin and eosin. Even at high magnification, such as in this photomicrograph, only slight differences are noted. Acidophils stain pinkish and are slightly smaller in size than the basophils, which stain pale blue. In a black and white photomicrograph, basophils appear darker than acidophils. **Chromophobes** (Co) are readily recognizable, since their cytoplasm is small and does not take up stain. Moreover, cords of chromophobes present clusters of **nuclei** (N) crowded together.

FIGURE 2 Pituitary gland. Pars intermedia. Human. Paraffin section. ×270.

The pars intermedia of the pituitary gland is situated between the **pars anterior** (PA) and the **pars nervosa** (PN). It is characterized by **basophils** (B), which are smaller than those of the pars anterior. Additionally, the pars intermedia contains **colloid** (Cl)-filled follicles, lined by pale, small, low cuboidal shaped cells (*arrows*). Note that some of the basophils extend into the pars nervosa. Numerous **blood vessels** (BV) and **pituicytes** (P) are evident in this area of the pars nervosa.

FIGURE 3 Pituitary gland. Pars nervosa. Paraffin section. ×132.

The pars nervosa of the pituitary gland is composed of elongated cells with long processes known as **pituicytes** (P), which are thought to be neuroglial in nature. These cells, which possess more or less oval nuclei, appear to support numerous unmyelinated nerve fibers traveling from the hypothalamus via the

hypothalamo-hypophyseal tract. These nerve fibers cannot be distinguished from the cytoplasm of pituicytes in a hematoxylin and eosin-stained preparation. Neurosecretory materials pass along these nerve fibers and are stored in expanded regions at the termination of the fibers, which are then referred to as **Herring bodies** (HB). Note that the pars nervosa resembles neural tissue. The *boxed area* is presented at a higher magnification in Figure 4.

FIGURE 4 Pituitary gland. Pars nervosa. Paraffin section. ×540.

This photomicrograph is a higher magnification of the *boxed area* of Figure 3. Note the numerous more or less oval **nuclei** (N) of the pituicytes, some of whose processes (*arrows*) are clearly evident at this magnification. The unmyelinated nerve fibers and processes of pituicytes make up the cellular network of the pars nervosa. The expanded terminal regions of the nerve fibers, which house neurosecretions, are known as **Herring bodies** (HB). Also observe the presence of **blood vessels** (BV) in the pars nervosa.

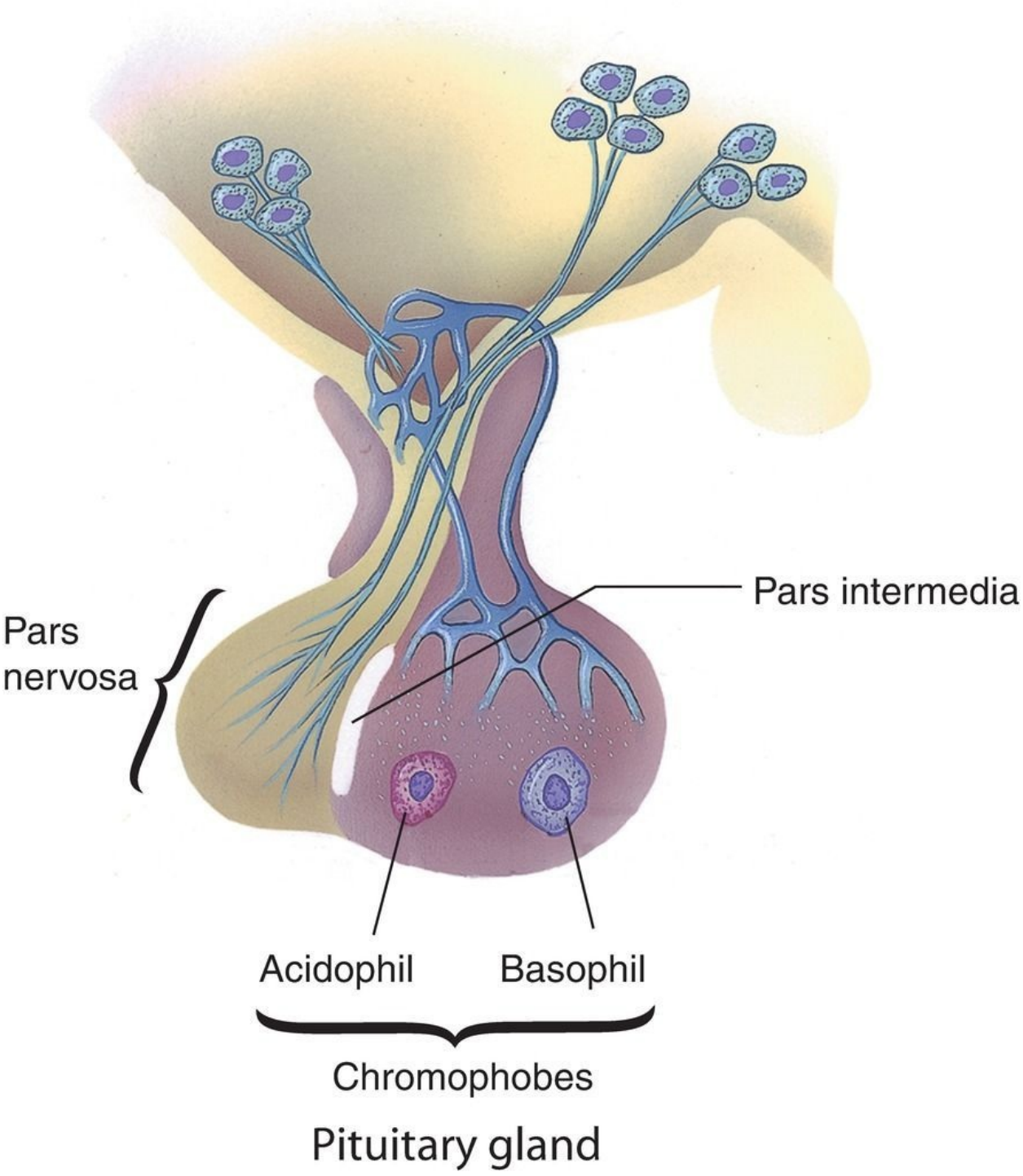

KEY					
A	acidophils	**Co**	chromophobes	**PA**	pars anterior
B	basophils	**HB**	Herring bodies	**PN**	pars nervosa
BV	blood vessels	**N**	nucleus		
CI	colloid	**P**	pituicytes		

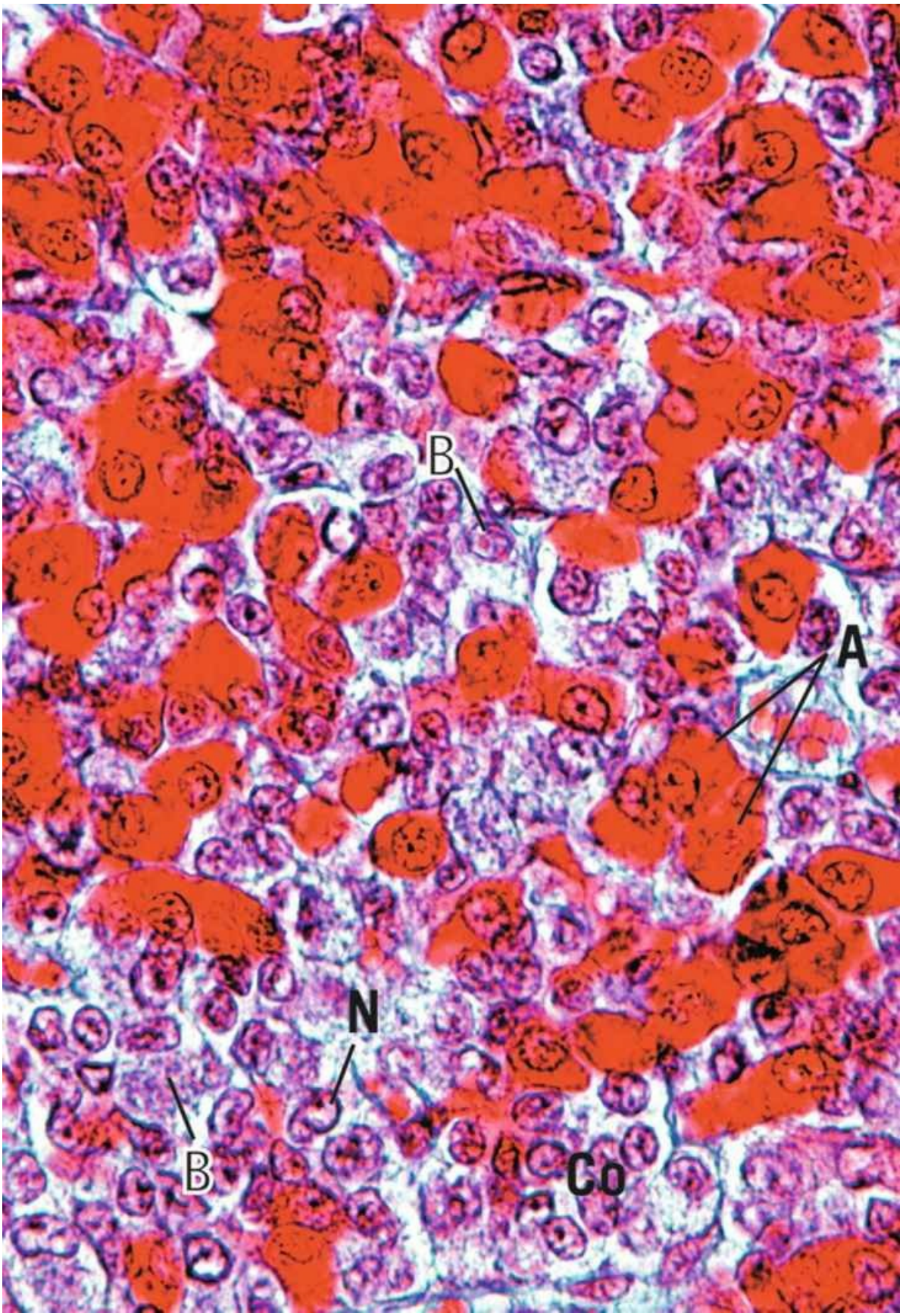
B
A
N
B
Co

FIGURE 1

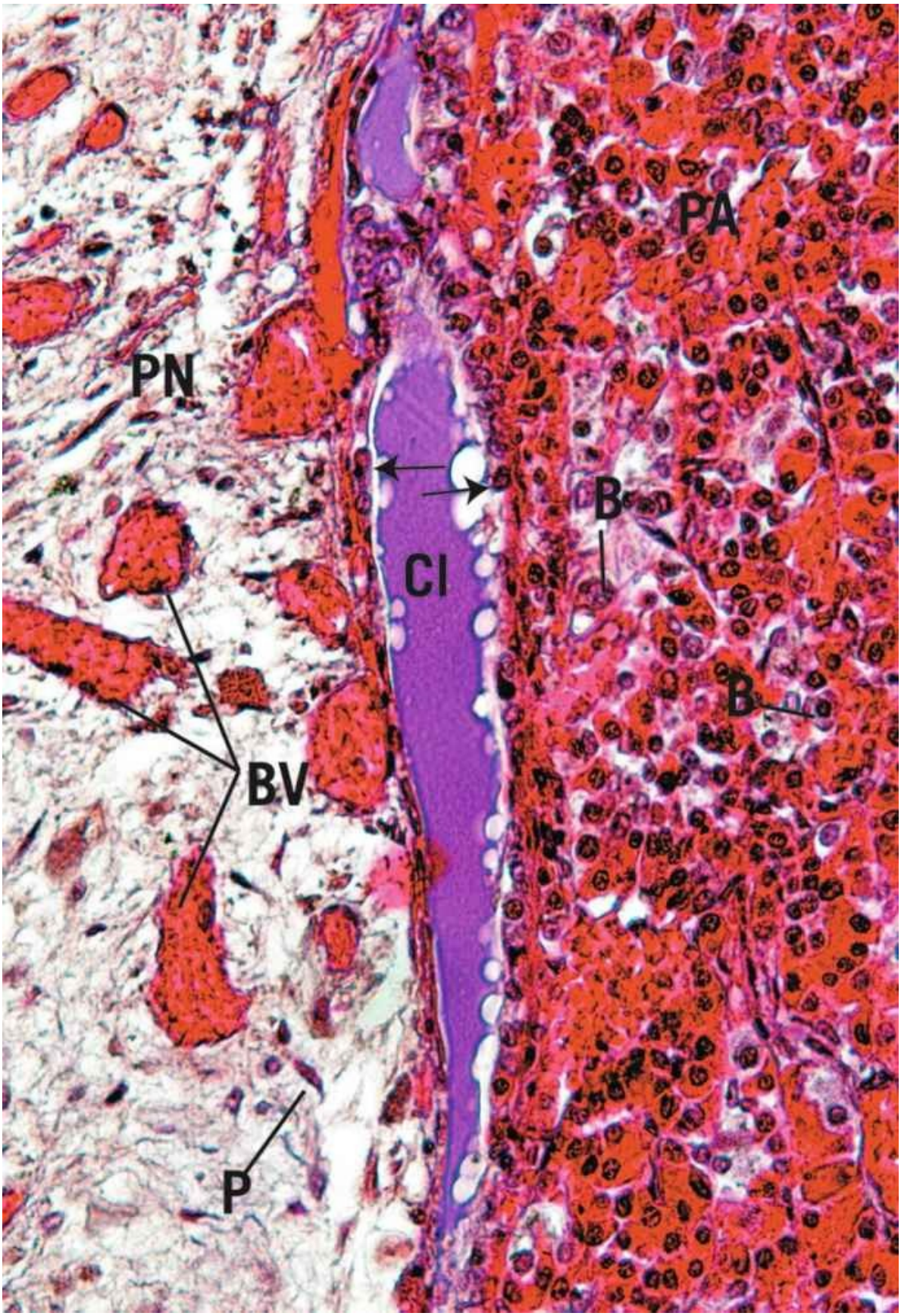
PA
PN
B
Cl
B
BV
P

FIGURE 2

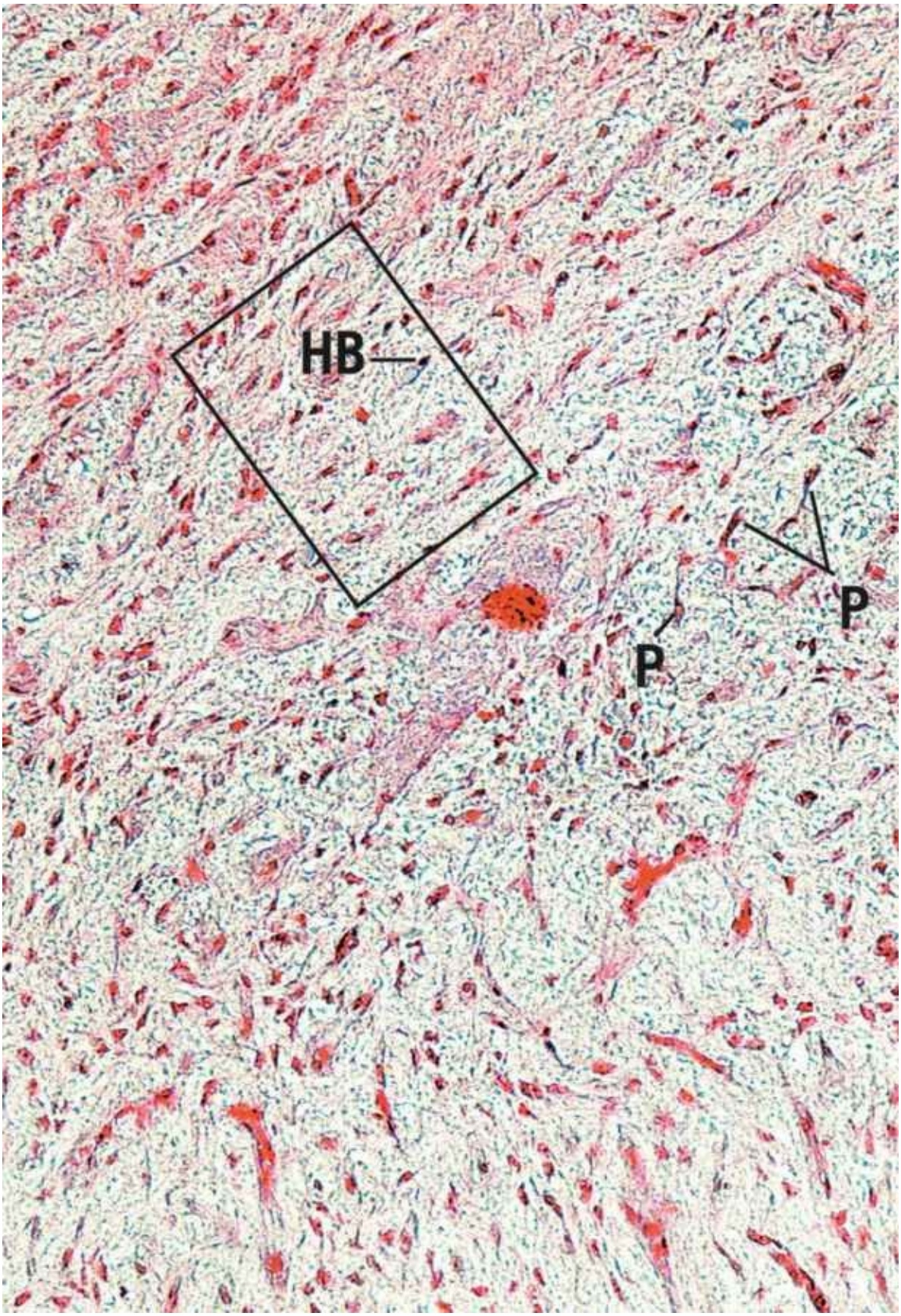
HB
P
P

FIGURE 3

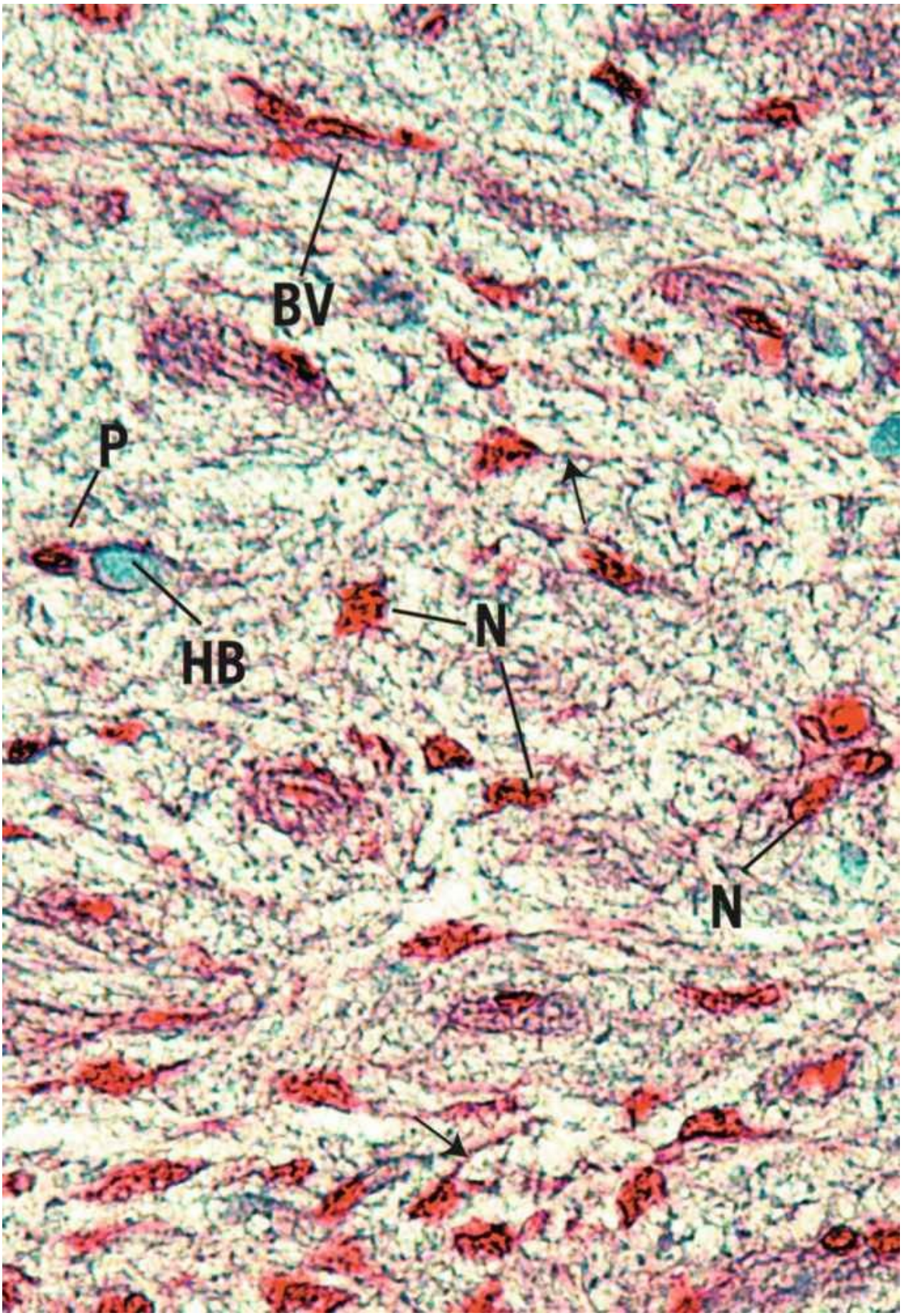
BV
P
HB
N
N

FIGURE 4

PLATE 10-3 Thyroid Gland, Parathyroid Gland

FIGURE 1 Thyroid gland. Monkey. Plastic section. ×132.

The capsule of the thyroid gland sends septa of connective tissue into the substance of the gland, subdividing it into incomplete lobules. This photomicrograph presents part of a lobule displaying many **follicles** (F) of varied sizes. Each follicle is surrounded by slender **connective tissue** (CT), which supports the follicles and brings **blood vessels** (BV) in close approximation. The follicles are composed of **follicular cells** (FC), whose low cuboidal morphology indicates that the cells are not producing secretory product. During the active secretory cycle, these cells become taller in morphology. In addition to the follicular cells, another parenchymal cell type is found in the thyroid gland. These cells do not border the colloid, are located on the periphery of the follicles, and are known as **parafollicular cells** (PF) or C cells. They are large and possess centrally placed round nuclei, and their cytoplasm appears paler.

FIGURE 2 Thyroid gland. Monkey. Plastic section. ×540.

The thyroid **follicle** (F) presented in this photomicrograph is surrounded by several other follicles and intervening **connective tissue** (CT). **Nuclei** (N) in the connective tissue may belong either to endothelial cells or to connective tissue cells. Since most capillaries are collapsed in excised thyroid tissue, it is often difficult to identify endothelial cells with any degree of certainty. The **follicular cells** (FC) are flattened, indicating that these cells are not actively secreting thyroglobulin. Note that the follicles are filled with a **colloid** (Cl) material. Observe the presence of a **parafollicular cell** (PF), which may be distinguished from the surrounding cells by its pale cytoplasm (*arrow*) and larger nucleus.

FIGURE 3 Thyroid and parathyroid glands. Monkey. Plastic section. ×132.

Although the **parathyroid** (PG) and **thyroid glands** (TG) are separated by their respective **capsules** (Ca), they are extremely close to each other. The capsule of the parathyroid gland sends **trabeculae** (T) of connective tissue carrying **blood vessels** (BV) into the substance of the gland. The parenchyma of the gland consists of two types of cells, namely, **chief cells** (CC), also known as principal cells, and **oxyphil cells** (OC). Chief cells are more numerous and possess darker-staining cytoplasm. Oxyphil cells stain lighter and are usually larger than chief cells, and their cell membranes are evident. A region similar to the *boxed area* is presented at a higher magnification in Figure 4.

FIGURE 4 Parathyroid gland. Monkey. Plastic section. ×540.

This photomicrograph is a region similar to the *boxed area* of Figure 3. The **chief cells** (CC) of the parathyroid gland form small cords surrounded by slender **connective tissue** (CT) elements and **blood vessels** (BV). The **nuclei** (N) of connective tissue cells may be easily recognized due to their elongated appearance. **Oxyphil cells** (OC) possess a paler cytoplasm, and frequently, the cell membranes are evident (*arrows*). The glands of older individuals may become infiltrated by adipocytes.

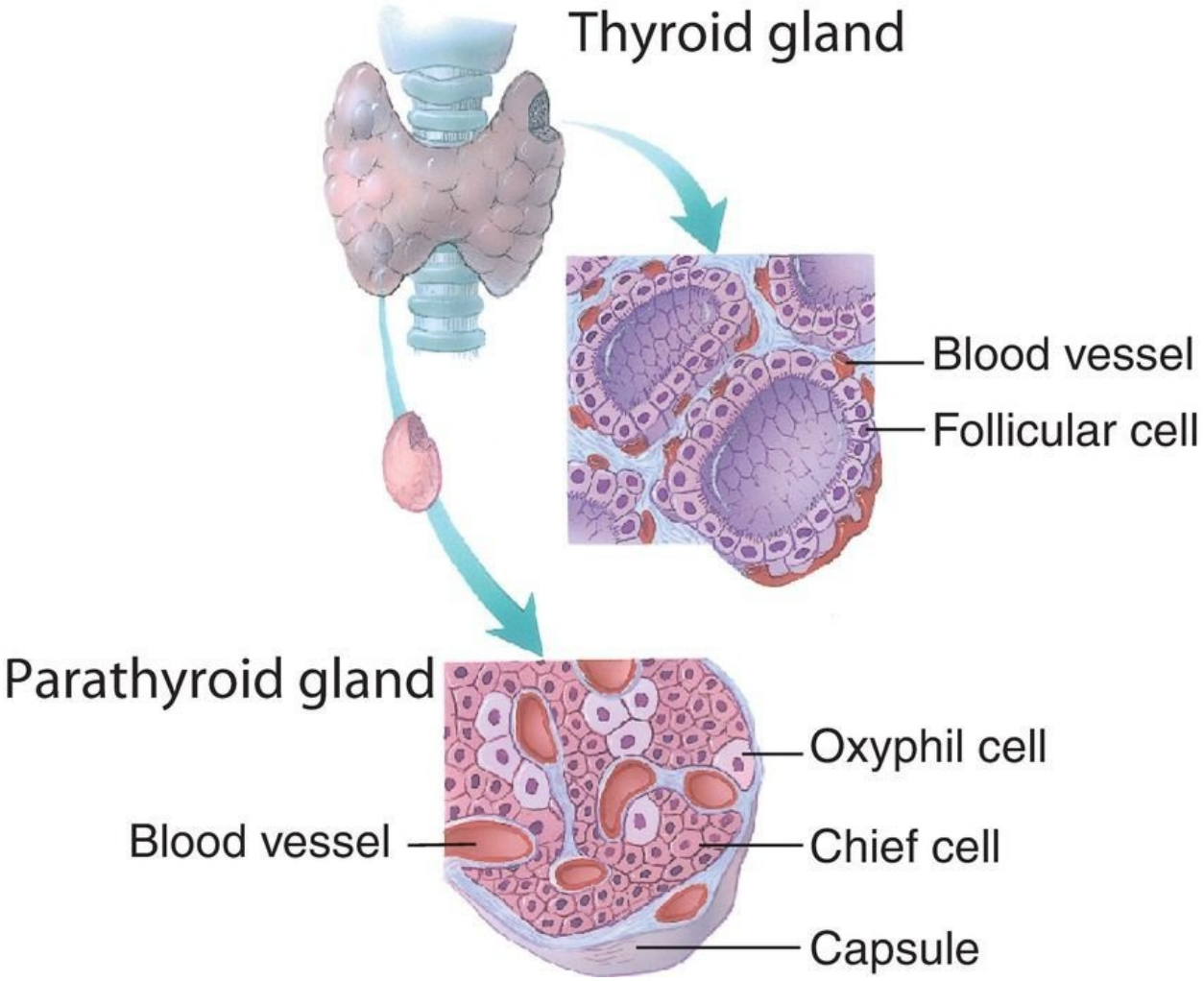

KEY

BV	blood vessels	**F**	follicle	**PF**	parafollicular cells
Ca	capsule	**FC**	follicular cells	**PG**	parathyroid gland
CC	chief cells	**N**	nucleus	**T**	trabeculae
Cl	colloid	**OC**	oxyphil cells	**TG**	thyroid gland
CT	connective tissue				

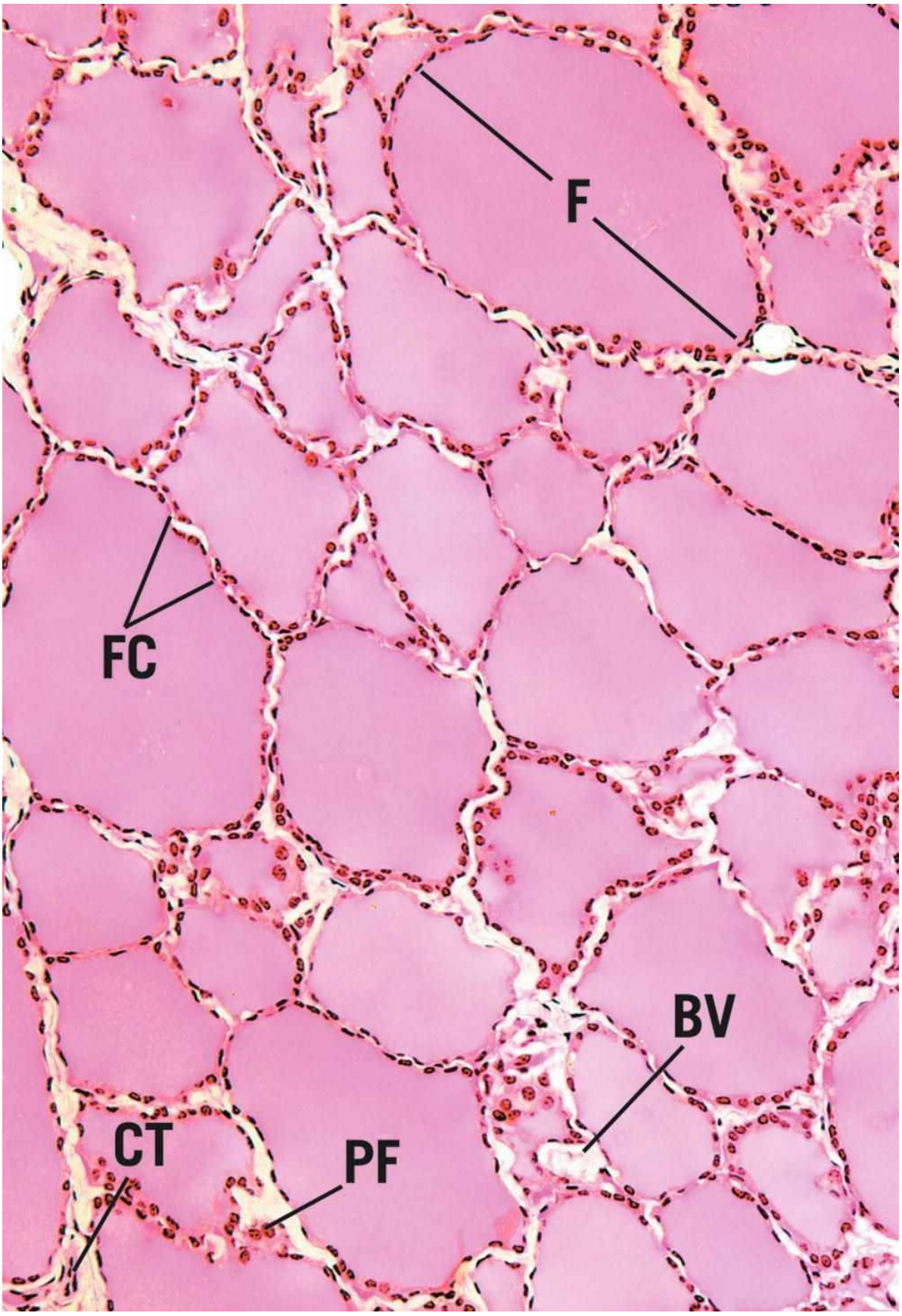
F
FC
BV
CT
PF

FIGURE 1

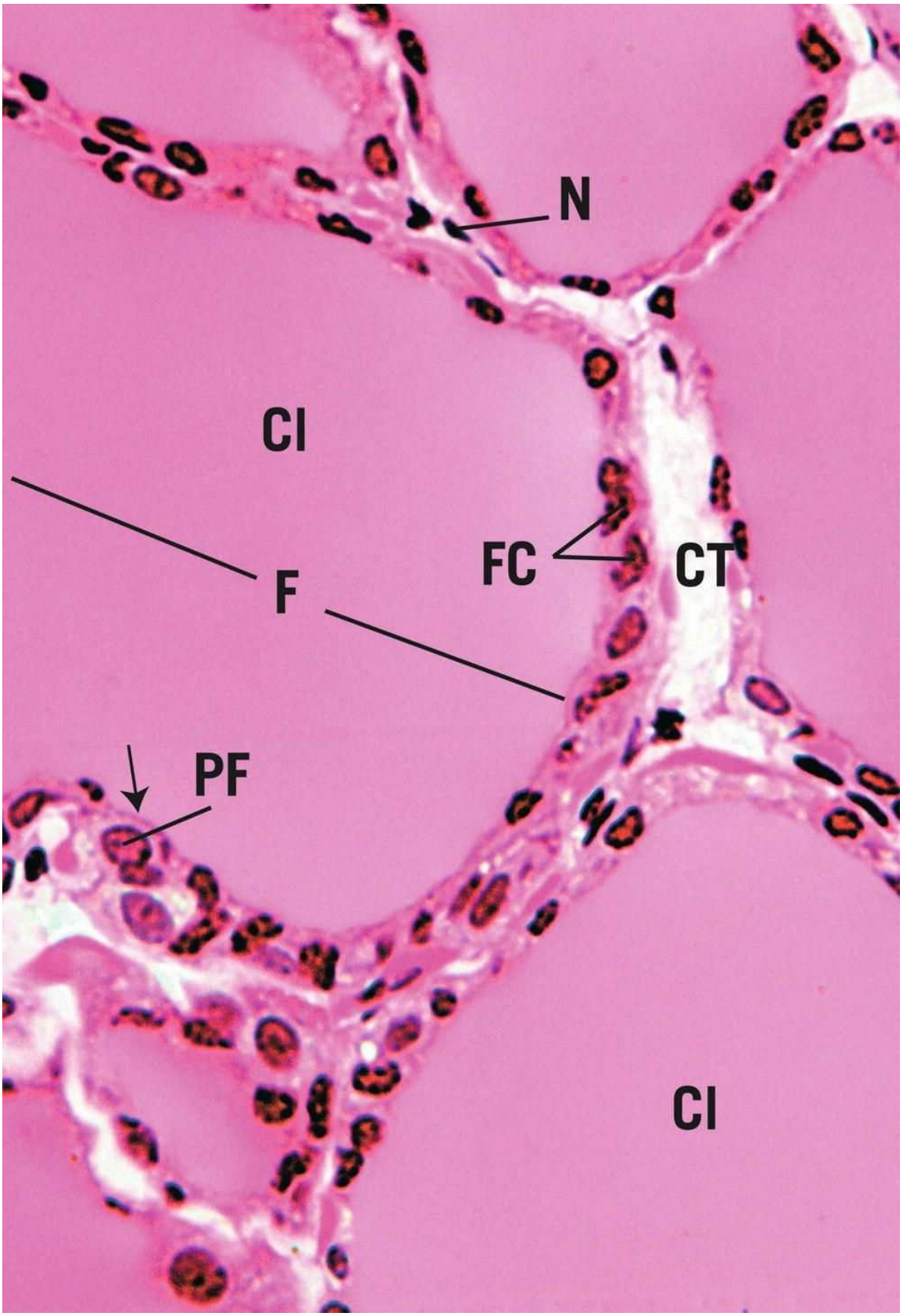
N
Cl
FC
CT
F
PF
Cl

FIGURE 2

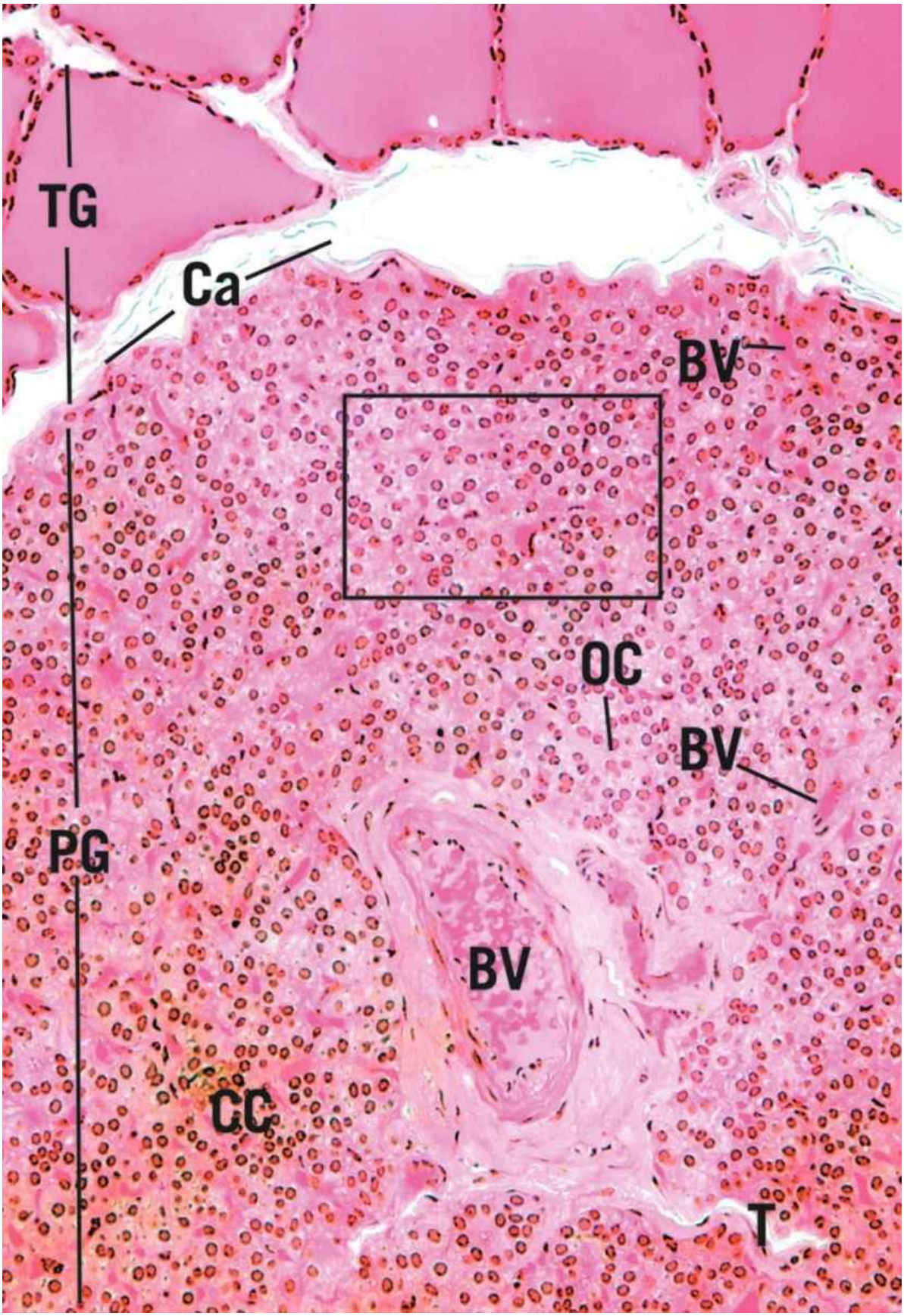
TG
Ca
BV
OC
BV
PG
BV
CC
T

FIGURE 3

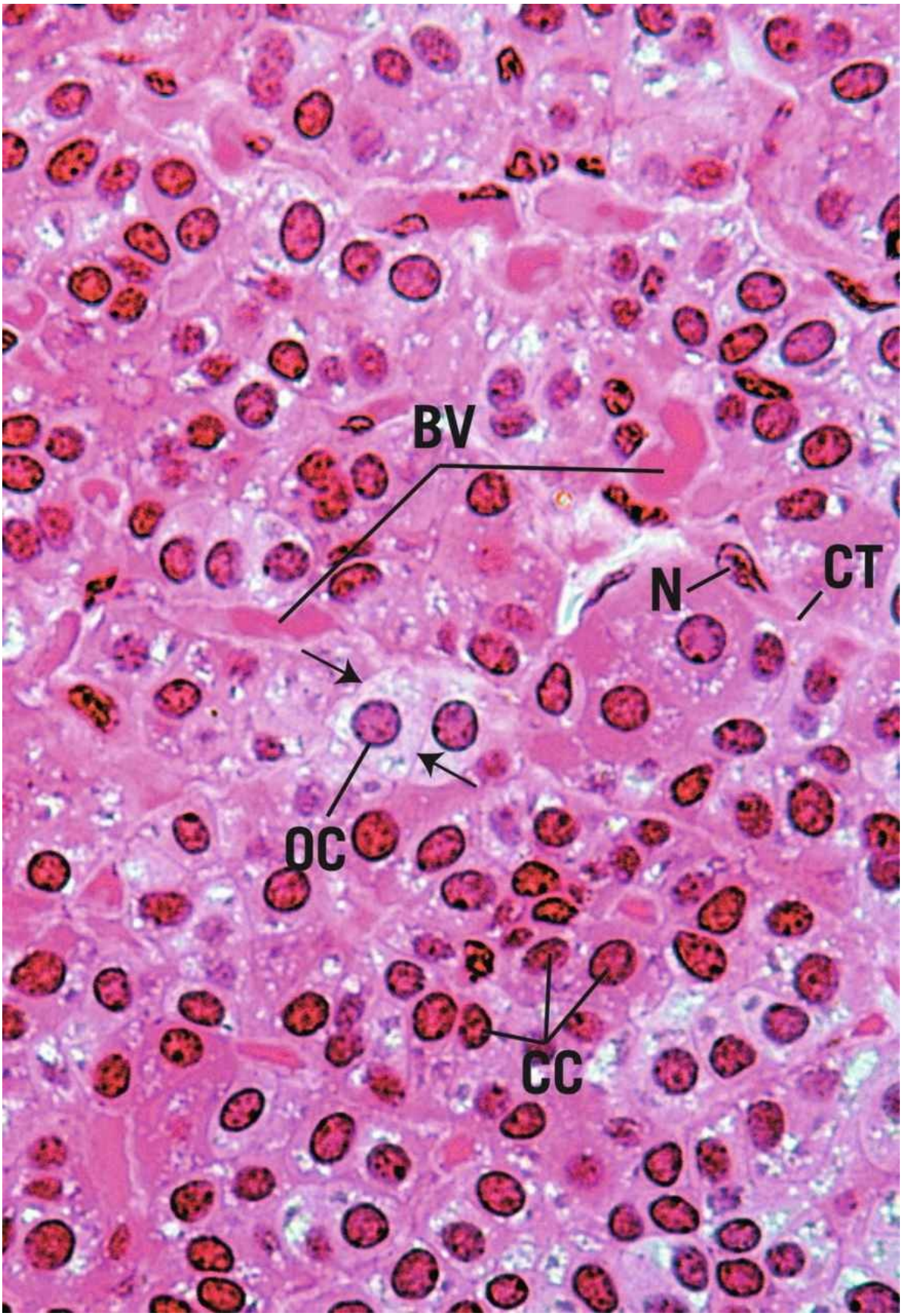
BV
N
CT
OC
CC

FIGURE 4

PLATE 10-4 Suprarenal Gland

FIGURE 1 Suprarenal gland. Paraffin section. ×14.

The suprarenal gland, usually embedded in **adipose tissue** (AT), is invested by a collagenous connective tissue **capsule** (Ca) that provides thin connective tissue elements that carry blood vessels and nerves into the substance of the gland. Since the **cortex** (Co) of the suprarenal gland completely surrounds the flattened **medulla** (M), it appears duplicated in any section that completely transects the gland. The cortex is divided into three concentric regions: the outermost **zona glomerulosa** (ZG), middle **zona fasciculata** (ZF), and the innermost **zona reticularis** (ZR). The medulla, which is always bounded by the zona reticularis, possesses several large **veins** (V), which are always accompanied by a considerable amount of connective tissue.

FIGURE 2 Suprarenal gland. Cortex. Monkey. Plastic section. ×132.

The collagenous connective tissue **capsule** (Ca) of the suprarenal gland is surrounded by adipose tissue through which **blood vessels** (BV) and **nerves** (Ne) reach the gland. The parenchymal cells of the cortex, immediately deep to the capsule, are arranged in an irregular array, forming the more or less oval to round clusters or arch-like cords of the **zona glomerulosa** (ZG). The cells of the **zona fasciculata** (ZF) form long, straight columns of cords oriented radially, each being one to two cells in width. These cells are larger than those of the zona glomerulosa. They present a vacuolated appearance due to the numerous lipid droplets that were extracted during processing and are often referred to as **spongiocytes** (Sp). The interstitium is richly vascularized by **blood vessels** (BV).

FIGURE 3 Suprarenal gland. Monkey. Plastic section. ×132.

The columnar arrangement of the cords of the **zona fasciculata** (ZF) is readily evident by viewing the architecture of the blood vessels indicated by the *arrows*. The cells in the deeper region of the zona fasciculata are smaller and appear denser than the more superficially located **spongiocytes** (Sp). Cells of the **zona reticularis** (ZR) are arranged in irregular, anastomosing cords whose interstices contain wide capillaries. The cords of the zona reticularis merge almost imperceptibly with those of the zona fasciculata. This is a relatively narrow region of the cortex. The **medulla** (M) is clearly evident since its cells are much larger than those of the zona reticularis. Moreover, numerous large **veins** (V) are characteristic of the medulla.

FIGURE 4 Suprarenal gland. Monkey. Plastic section. ×540.

The **capsule** (Ca) of the suprarenal gland displays its **collagen fibers** (Cf) and the **nuclei** (N) of the fibroblasts. The **zona glomerulosa** (ZG), which occupies the upper part of the photomicrograph, displays relatively small cells with few vacuoles (*arrows*). The lower part of the photomicrograph demonstrates the **zona fasciculata** (ZF), whose cells are larger and display a more vacuolated (*arrowheads*) appearance. Note the presence of **connective tissue** (CT) elements and **blood vessels** (BV) in the interstitium between cords of parenchymal cells.

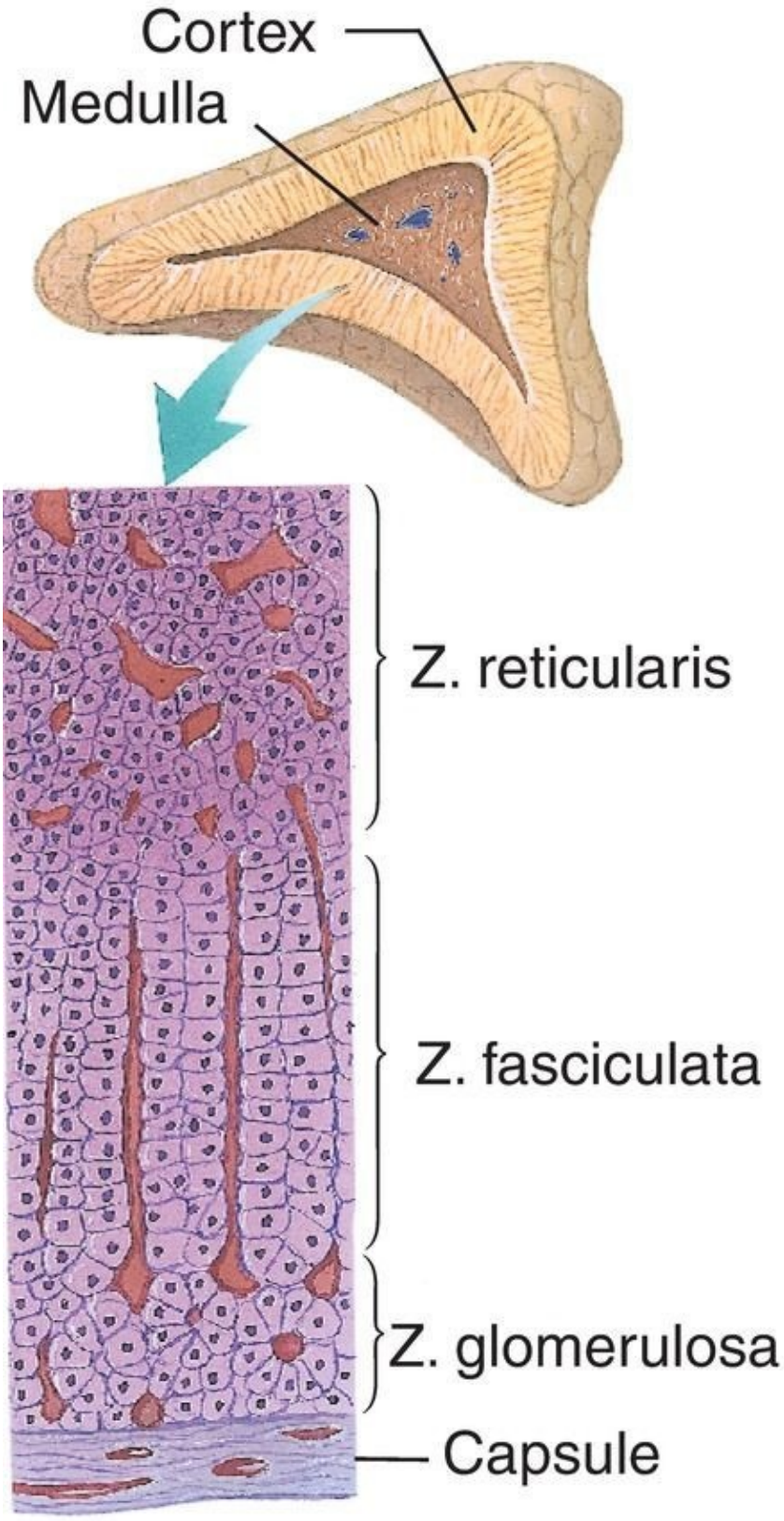

Suprarenal gland

KEY

AT	adipose tissue	**CT**	connective tissue	**V**	veins
BV	blood vessels	**M**	medulla	**ZF**	zona fasciculata
Ca	capsule	**N**	nuclei	**ZG**	zona glomerulosa
Cf	collagen fibers	**Ne**	nerves	**ZR**	zona reticularis
Co	cortex	**Sp**	spongiocytes		

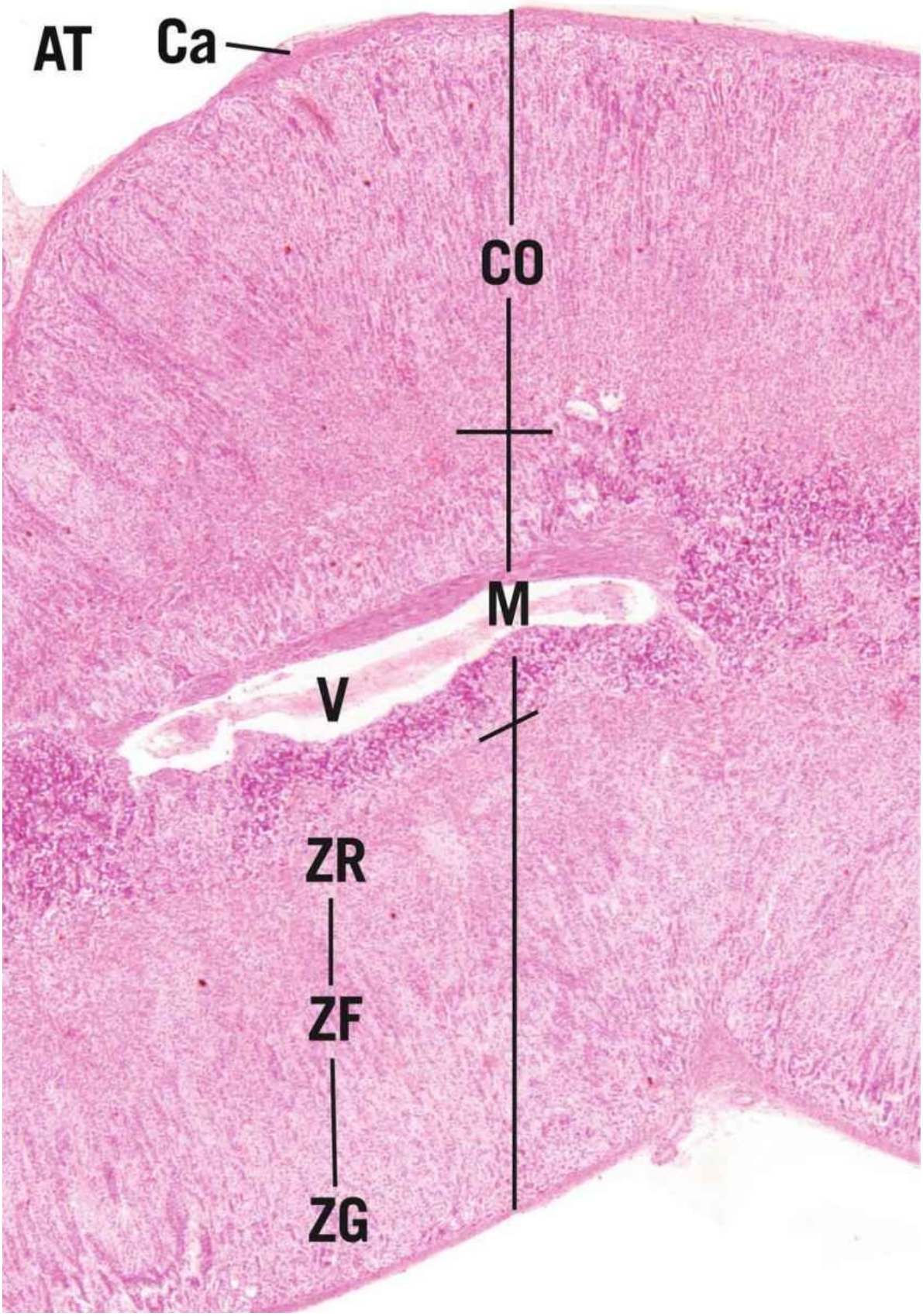
AT
Ca
CO
M
V
ZR
ZF
ZG

FIGURE 1

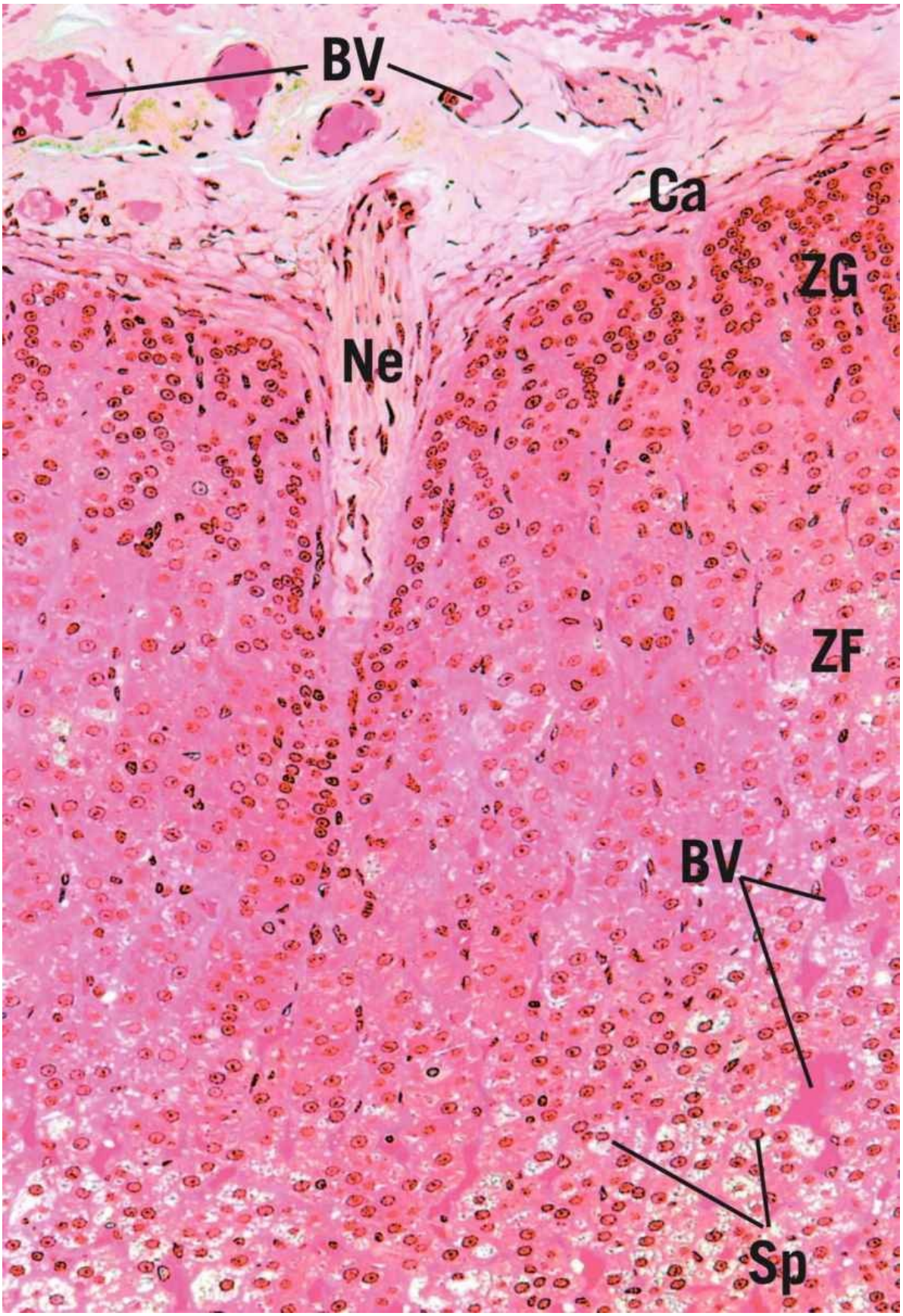
BV
Ca
ZG
Ne
ZF
BV
Sp

FIGURE 2

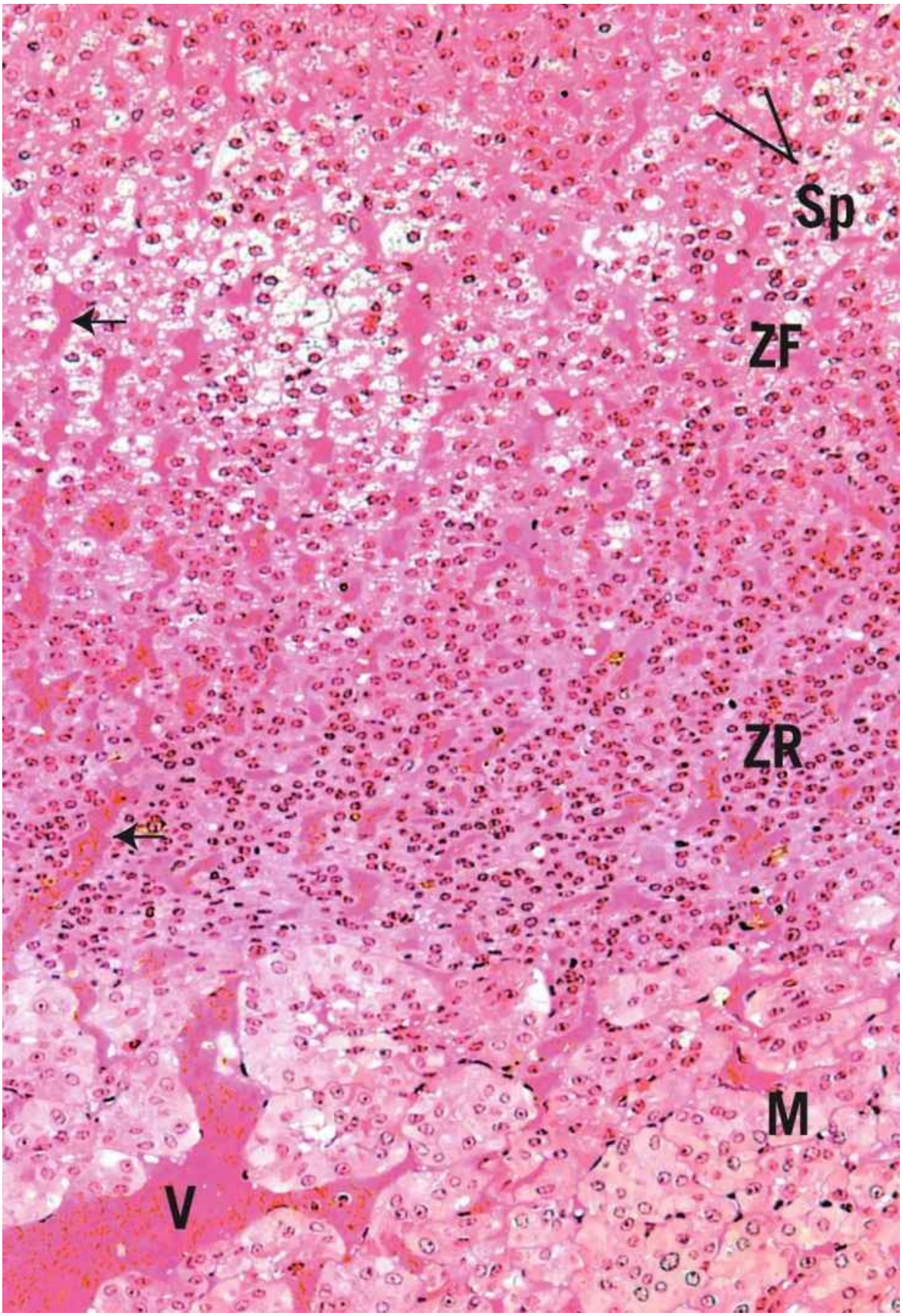
Sp
ZF
ZR
M
V

FIGURE 3

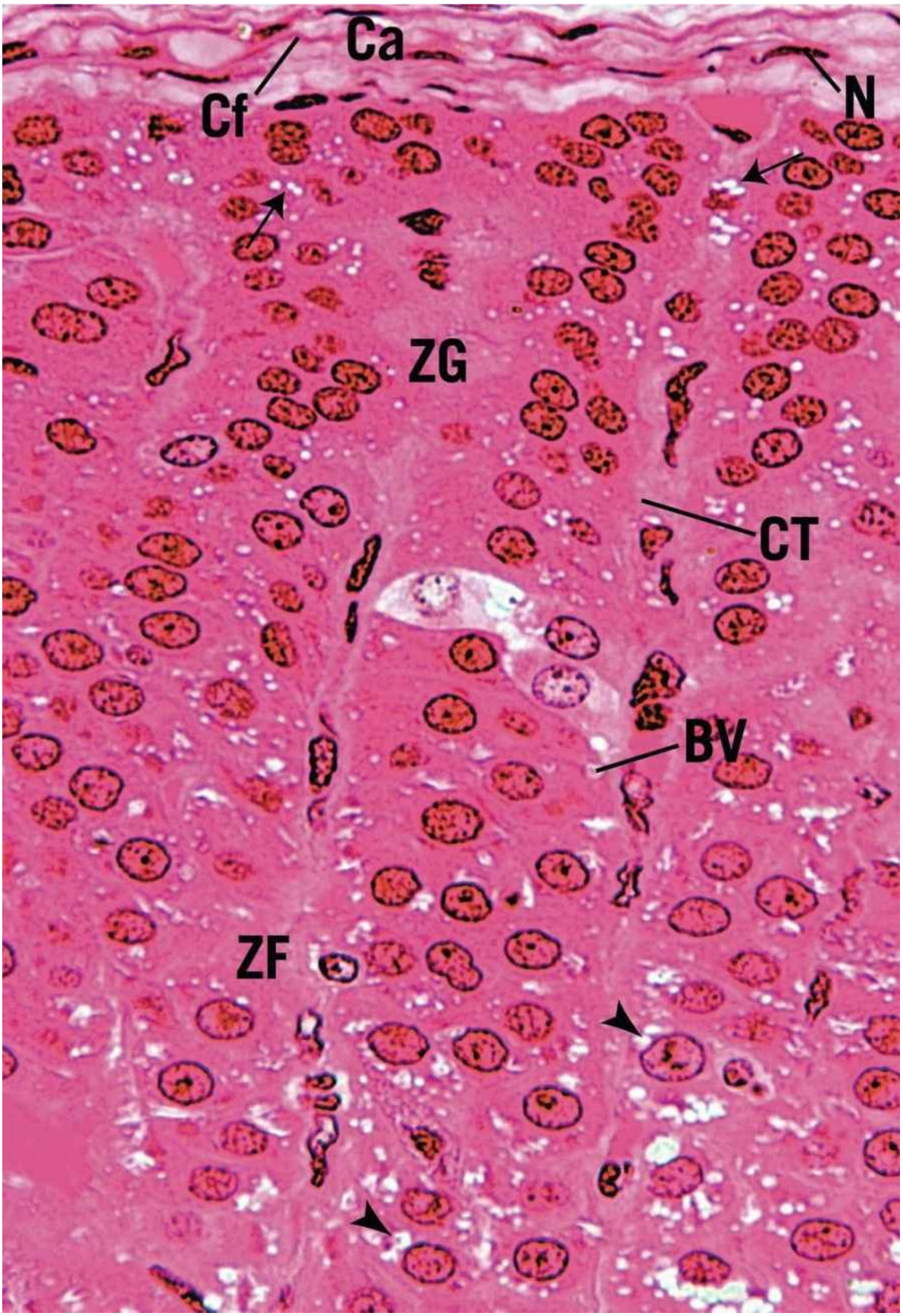
Ca
Cf
N
ZG
CT
BV
ZF

FIGURE 4

PLATE 10-5 Suprarenal Gland, Pineal Body

FIGURE 1 Suprarenal gland. Cortex. Monkey. Plastic section. ×540.

The upper part of this photomicrograph presents the border between the **zona fasciculata** (ZF) and the **zona reticularis** (ZR). Note that the **spongiocytes** (Sp) of the fasciculata are larger and more vacuolated than the cells of the reticularis. The parenchymal cells of the zona reticularis are arranged in haphazardly anastomosing cords. The interstitium of both regions house large capillaries containing **red blood cells** (RBC). *Inset*. **Zona fasciculata. Monkey. Plastic section.** ×540. The **spongiocytes** (Sp) of the zona fasciculata are of two different sizes. Those positioned more superficially in the cortex, as in this *inset*, are larger and more vacuolated (*arrows*) than spongiocytes close to the zona reticularis.

FIGURE 2 Suprarenal gland. Medulla. Monkey. Plastic section. ×270.

The cells of the adrenal medulla, often referred to as **chromaffin cells** (ChC), are arranged in round to ovoid clusters or in irregularly arranged short cords. The cells are large and more or less round to polyhedral in shape with a pale **cytoplasm** (Cy) and vesicular-appearing **nucleus** (N), displaying a single, large **nucleolus** (n). The interstitium presents large **veins** (V) and an extensive **capillary** (Cp) network. Large ganglion cells are occasionally noted.

FIGURE 3 Pineal body. Human. Paraffin section. ×132.

The pineal body is covered by a capsule of connective tissue derived from the pia mater. From this capsule, connective tissue **trabeculae** (T) enter the substance of the pineal body, subdividing it into numerous incomplete **lobules**

(Lo). Nerves and **blood vessels** (BV) travel in the trabeculae to be distributed throughout the pineal, providing it with a rich vascular supply. In addition to endothelial and connective tissue cells, two other types of cells are present in the pineal, namely, the parenchymal cells, known as **pinealocytes** (Pi), and **neuroglial supporting cells** (Ng). A characteristic feature of the pineal body is the deposit of calcified material known as corpora arenacea or **brain sand** (BS). The *boxed area* is presented at a higher magnification in Figure 4.

FIGURE 4 Pineal body. Human. Paraffin section. ×540.

This photomicrograph is a higher magnification of the *boxed area* of Figure 3. With the use of hematoxylin and eosin stain, only the nuclei of the two cell types are clearly evident. The larger, paler, more numerous nuclei belong to the **pinealocytes** (Pi). The smaller, denser nuclei are those of the **neuroglial cells** (Ng). The pale background is composed of the long, intertwining processes of these two cell types. The center of the photomicrograph is occupied by **brain sand** (BS). Observe that these concretions increase in size by apposition of layers on the surface of the calcified material, as may be noted at the *arrow*.

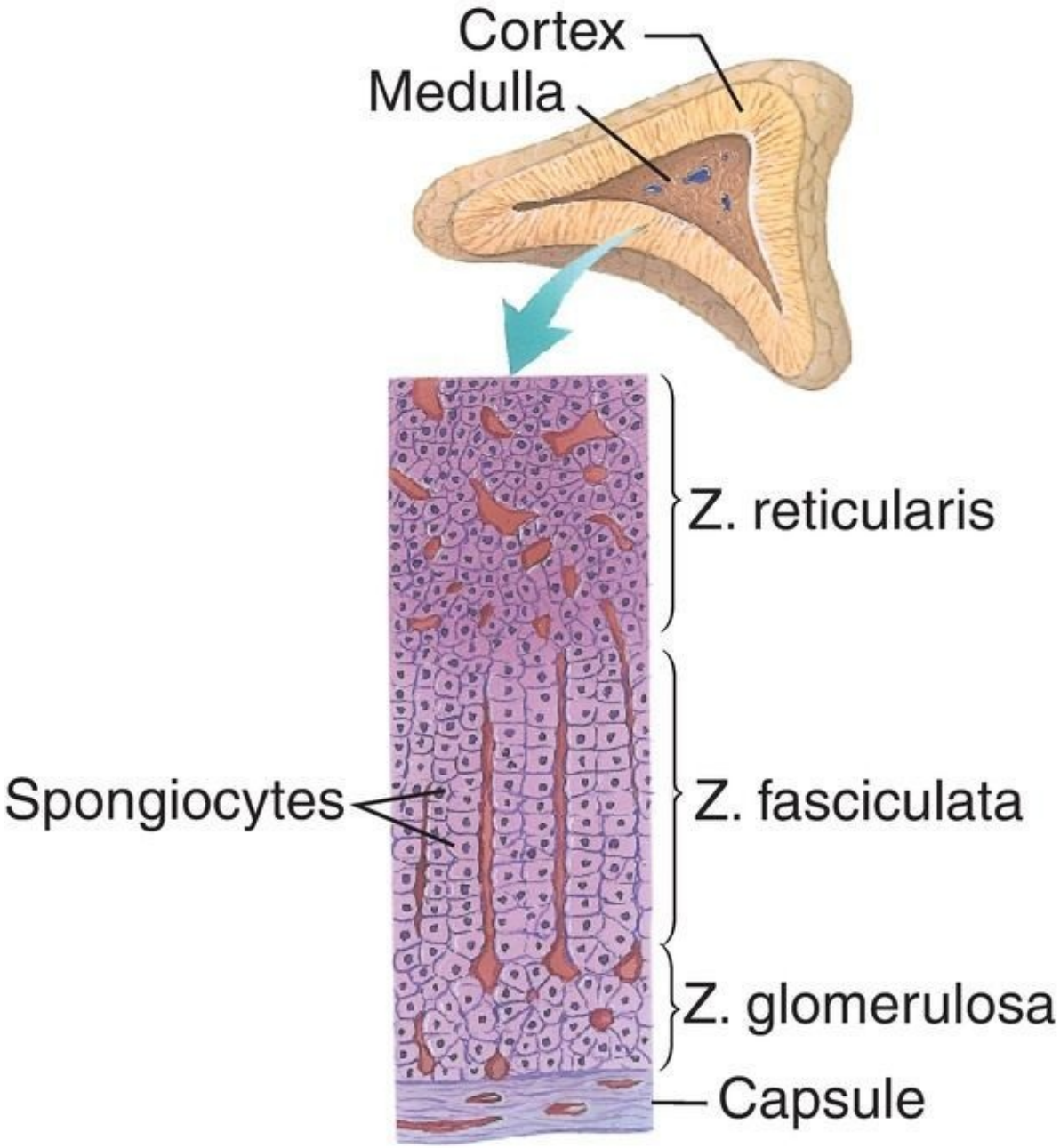

Suprarenal gland

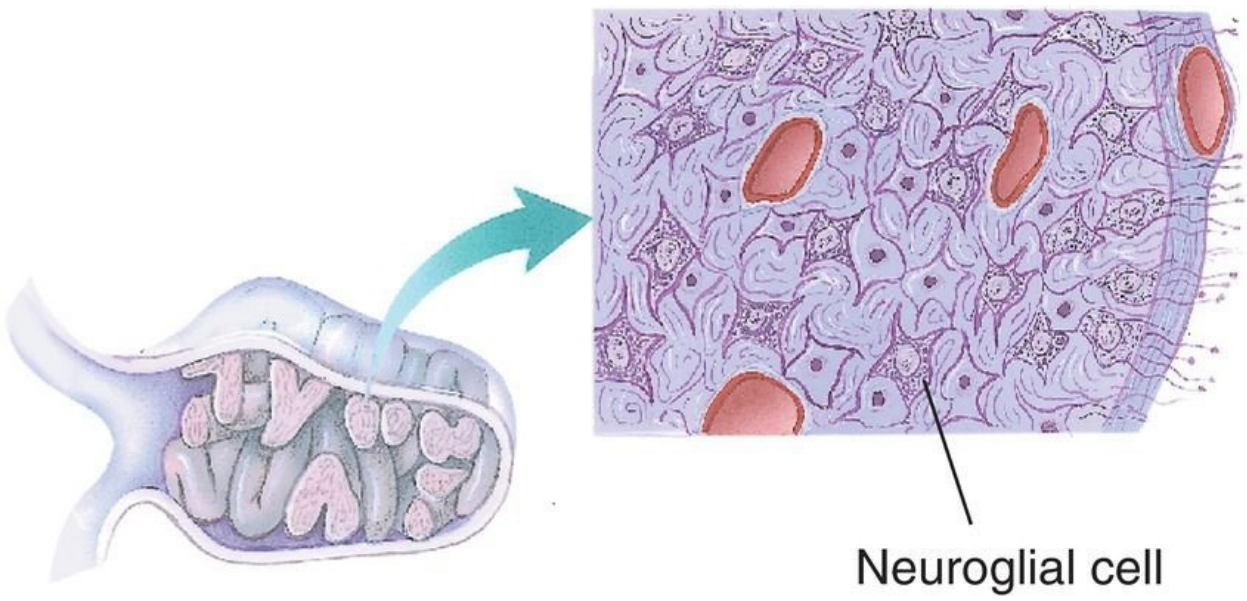

Pineal body

KEY					
BS	brain sand	**N**	nucleus	**Sp**	spongiocytes
BV	blood vessels	**n**	nucleolus	**T**	trabeculate
ChC	chromaffin cells	**Ng**	neuroglial cells	**V**	veins
Cp	capillaries	**Pi**	pinealocytes	**ZF**	zona fasciculata
Cy	cytoplasm	**RBC**	red blood cells	**ZR**	zona reticularis
Lo	lobules				

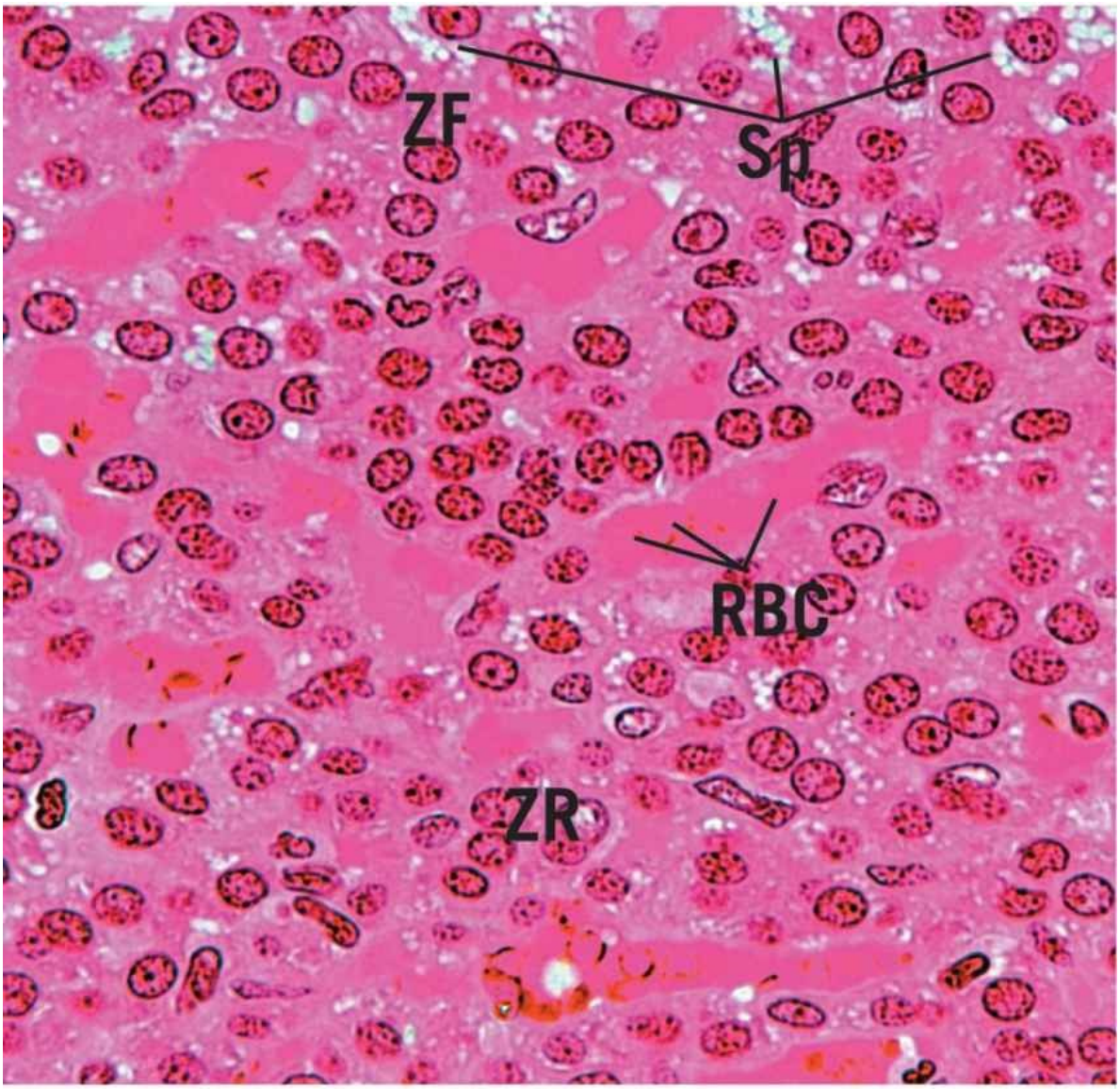
ZF
Sp
RBC
ZR

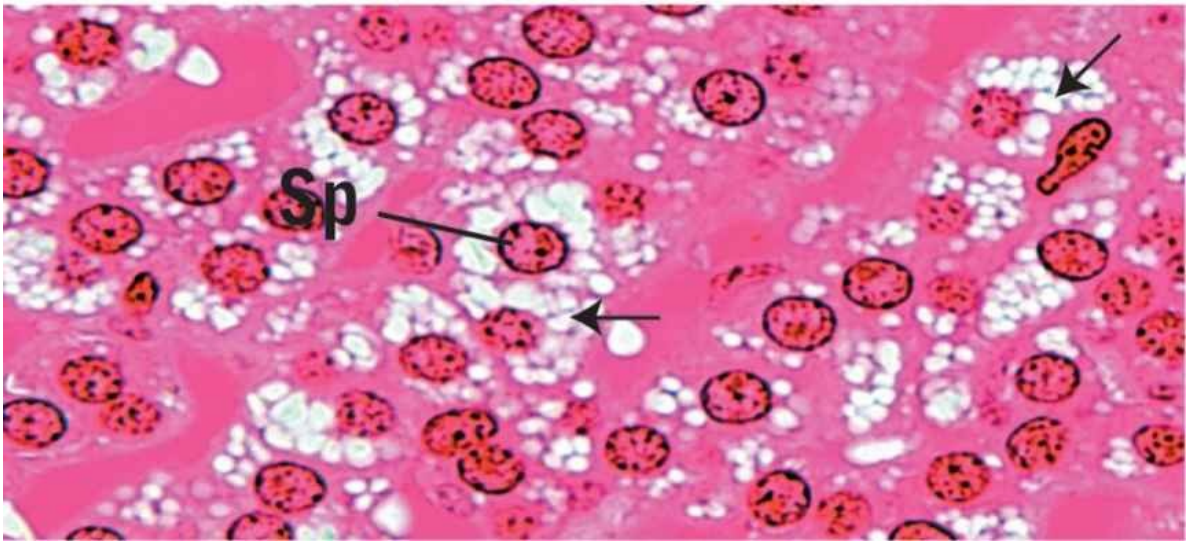
Sp

FIGURE 1

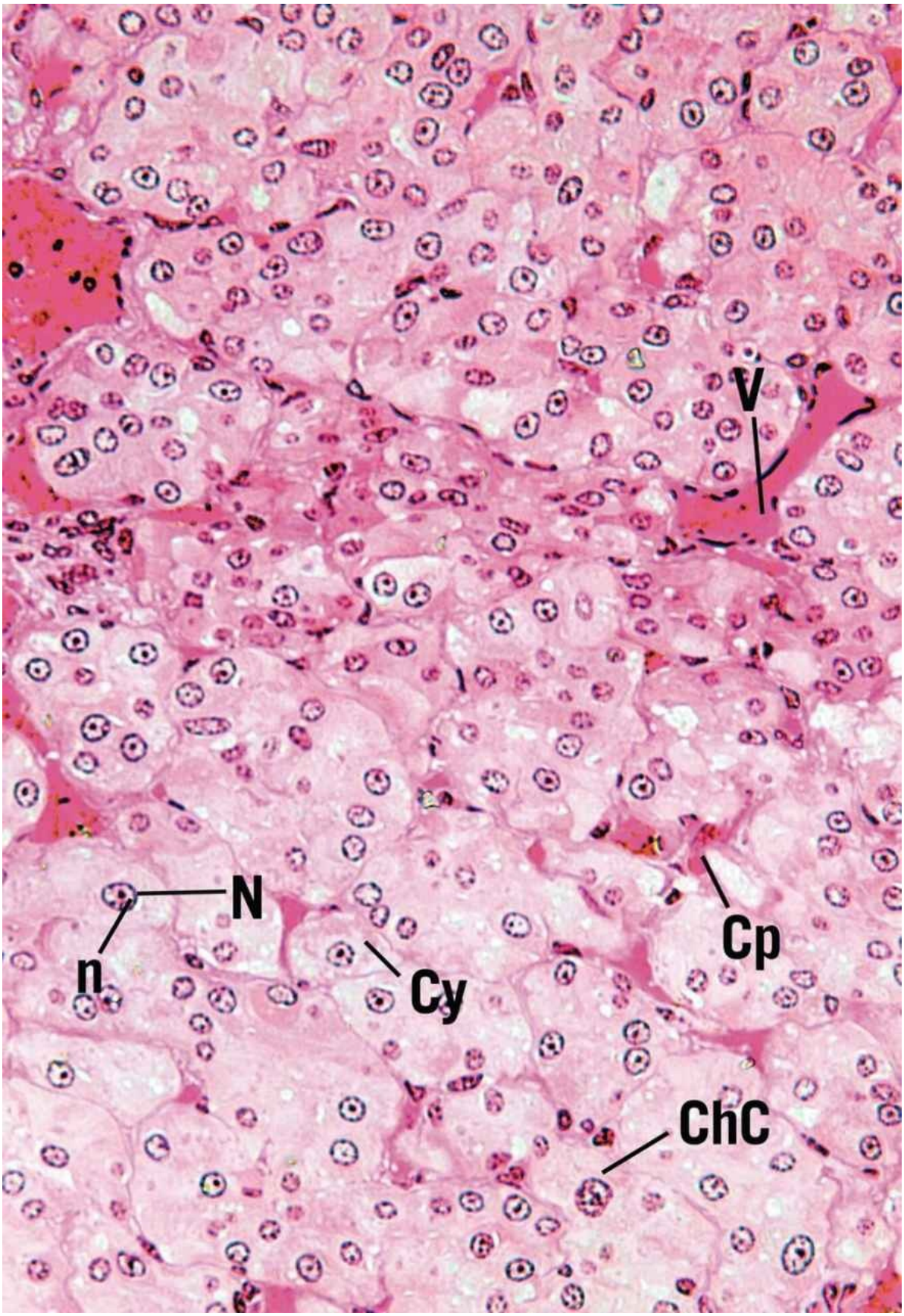
V
N
n
Cy
Cp
ChC

FIGURE 2

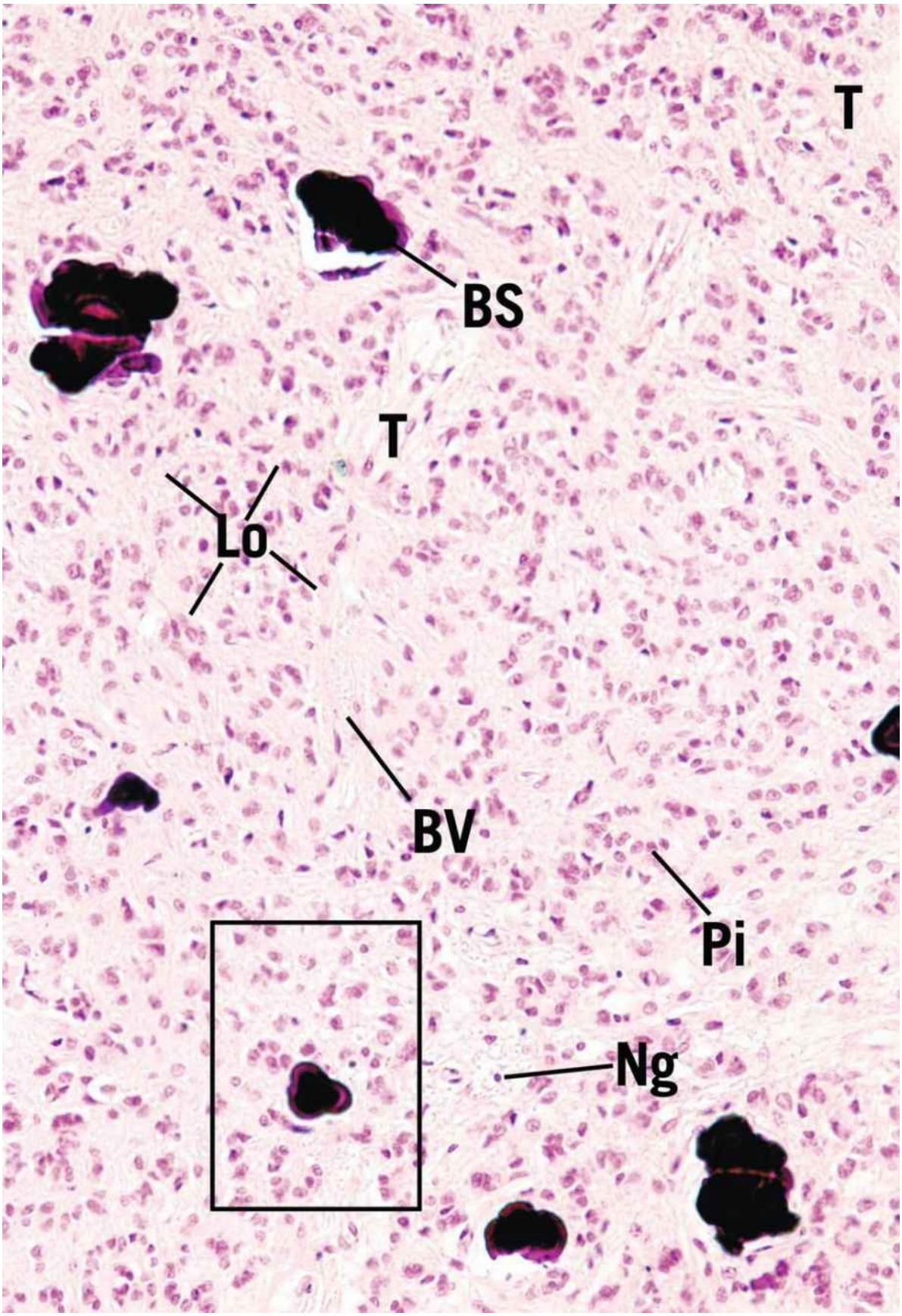
T
BS
T
Lo
BV
Pi
Ng

FIGURE 3

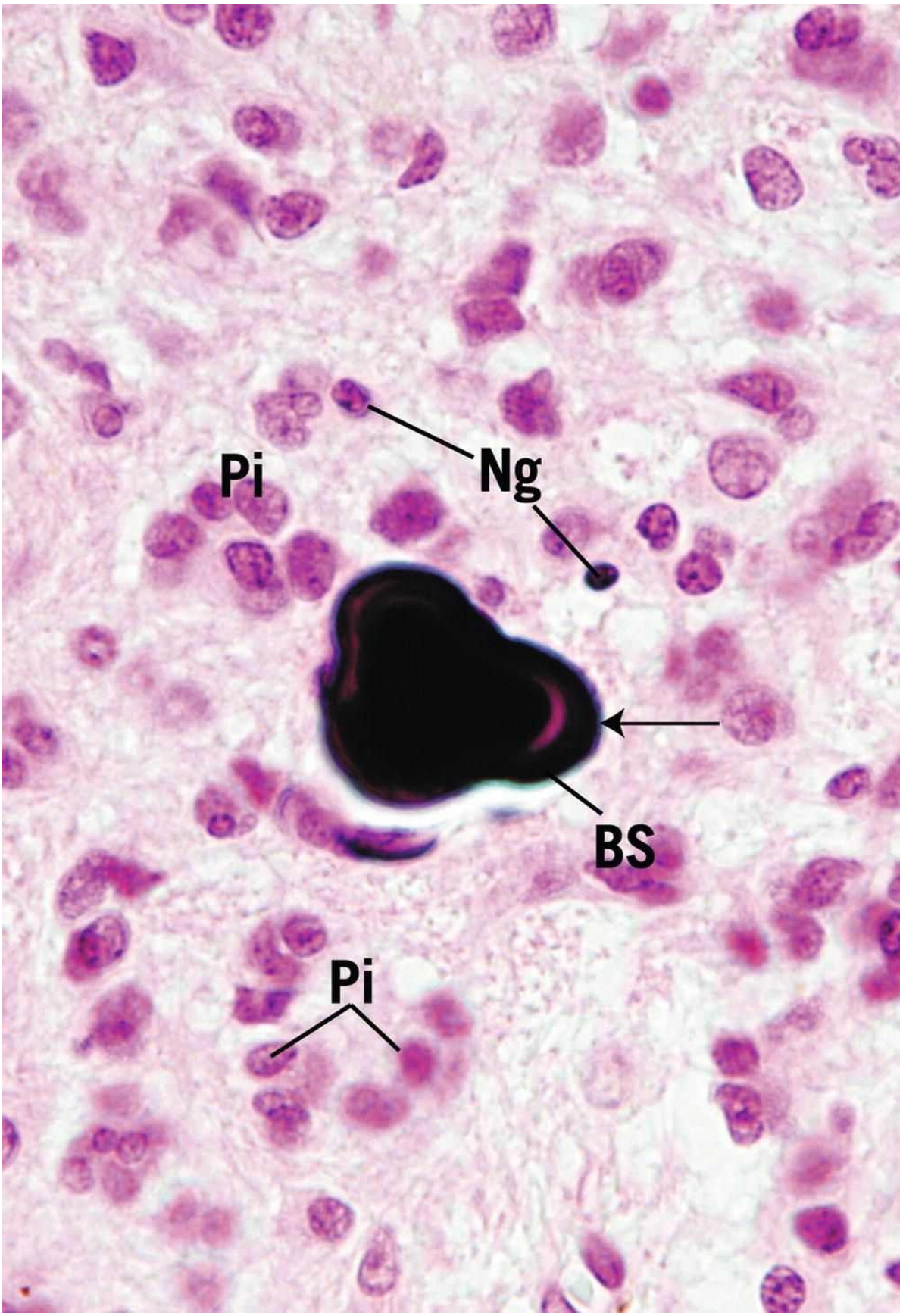
Pi
Ng
BS
Pi

FIGURE 4

PLATE 10-6 Pituitary Gland, Electron Microscopy

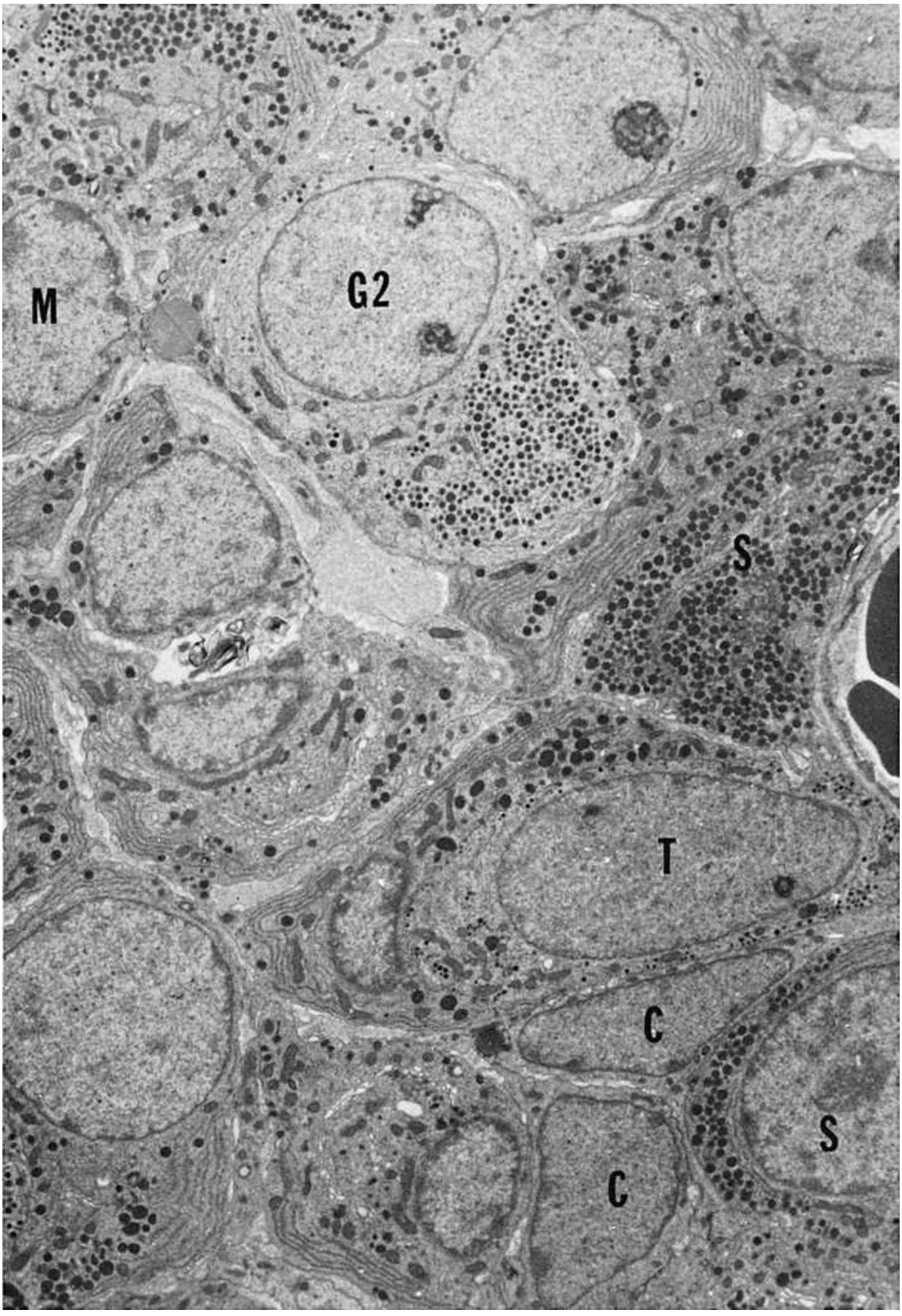
M
G2
S
T
C
C
S

FIGURE 1

FIGURE 1 Pituitary gland. Pars anterior. Electron microscopy. ×4,950.

Although considerable controversy surrounds the precise fine structural identification of the cells of the pars anterior, it is reasonably certain that the several cell types presented in this electron micrograph are acidophils, basophils, and chromophobes, as observed by light microscopy. The acidophils are **somatotropes** (S) and **mammotropes** (M), whereas only two types of basophils are included in this electron micrograph, namely, **type II gonadotropes** (G2) and **thyrotropes** (T). The **chromophobes** (C) may be recognized by the absence of secretory granules in their cytoplasm. (From Poole M. Cellular distribution within the rat adenhypophysis: a morphometric study. Anat Rec 1982;204:45–53.)

PLATE 10-7 Pituitary Gland, Electron Microscopy

GN
FS
FS

FIGURE 1

FIGURE 1 Pituitary gland. Rat. Electron microscopy. ×8,936.

The pars distalis of the rat pituitary houses various cell types, two of which are represented here. The granule-containing **gonadotrophs** (GN) are surrounded by nongranular **folliculostellate cells** (FS), whose processes are demarcated by *arrows*. The functions of folliculostellate cells are in question, although some believe them to be supportive, phagocytic, regenerative, or secretory in nature. (From Strokreef JC, Reifel CW, Shin SH. A possible phagocytic role for folliculo-stellate cells of anterior pituitary following estrogen withdrawal from primed male rats. Cell Tissue Res 1986;243:255–261.)

Selected Review of Histologic Images

REVIEW PLATE 10-1

FIGURE 1 Pituitary gland. Pars anterior. Human. Paraffin section. Masson stain. ×270.

The pars anterior of the pituitary gland is derived from the epithelium of the pharyngeal roof and is composed of parenchymal cells arranged in thick cords. These cords of cells are surrounded by a rich **vascular tissue** (BV) whose blood carries their secretions to their target cells. Three types of parenchymal cells are visible with this stain, those whose granules stain red, known as **acidophils** (A), those whose granules stain blue, known as **basophils** (B), and those whose cytoplasm is limited and is devoid of granules, known as **chromophobes** (C). Because chromophobes have very little cytoplasm, the nuclei of the cells are very closely clustered, making them easy to recognize.

FIGURE 2 Pituitary gland. Pars nervosa. Human. Paraffin section. Masson stain. ×270.

The pars nervosa of the pituitary gland is derived from the hypothalamus and is composed of axons of neurons located in the paraventricular and supraoptic nuclei of the hypothalamus. The axons display expanded regions both along their length as well as at their termini, and these swellings, known as **Herring bodies** (*arrows*), house vasopressin or oxytocin, depending on the origin of the axon. They release their hormones into the connective tissue surrounding **blood vessels** (BV). **Pituicytes** (P), neuroglia-like cells, envelop these axons, providing physical and metabolic support.

FIGURE 3 Thyroid gland. Human. Paraffin section. ×132.

This is a paraffin section of the human thyroid that is similar to the plastic section of the monkey thyroid depicted in Figure 1 of this plate. The low cuboidal **follicular cells** (FC) form the **follicles** (F) that are filled with **colloid** (Col).

FIGURE 4 Thyroid gland. Human. Paraffin section. ×540.

This is a higher magnification of a region similar to the previous image. The low cuboidal **follicular cells** (FC) are clearly evident as are the **parafollicular cells** (PFC) whose clear cytoplasm is responsible for their additional name, that is, "clear cells." Note also that the nuclei of the follicular cells are dark, whereas the nuclei of the parafollicular cells are stained much lighter.

KEY

A	acidophil	**C**	chromophobe	**P**	pituicyte
B	basophil	**Col**	colloid	**PFC**	parafollicular cell
BV	vascular tissue (blood vessel)	**F**	follicle		
		FC	follicular cell		

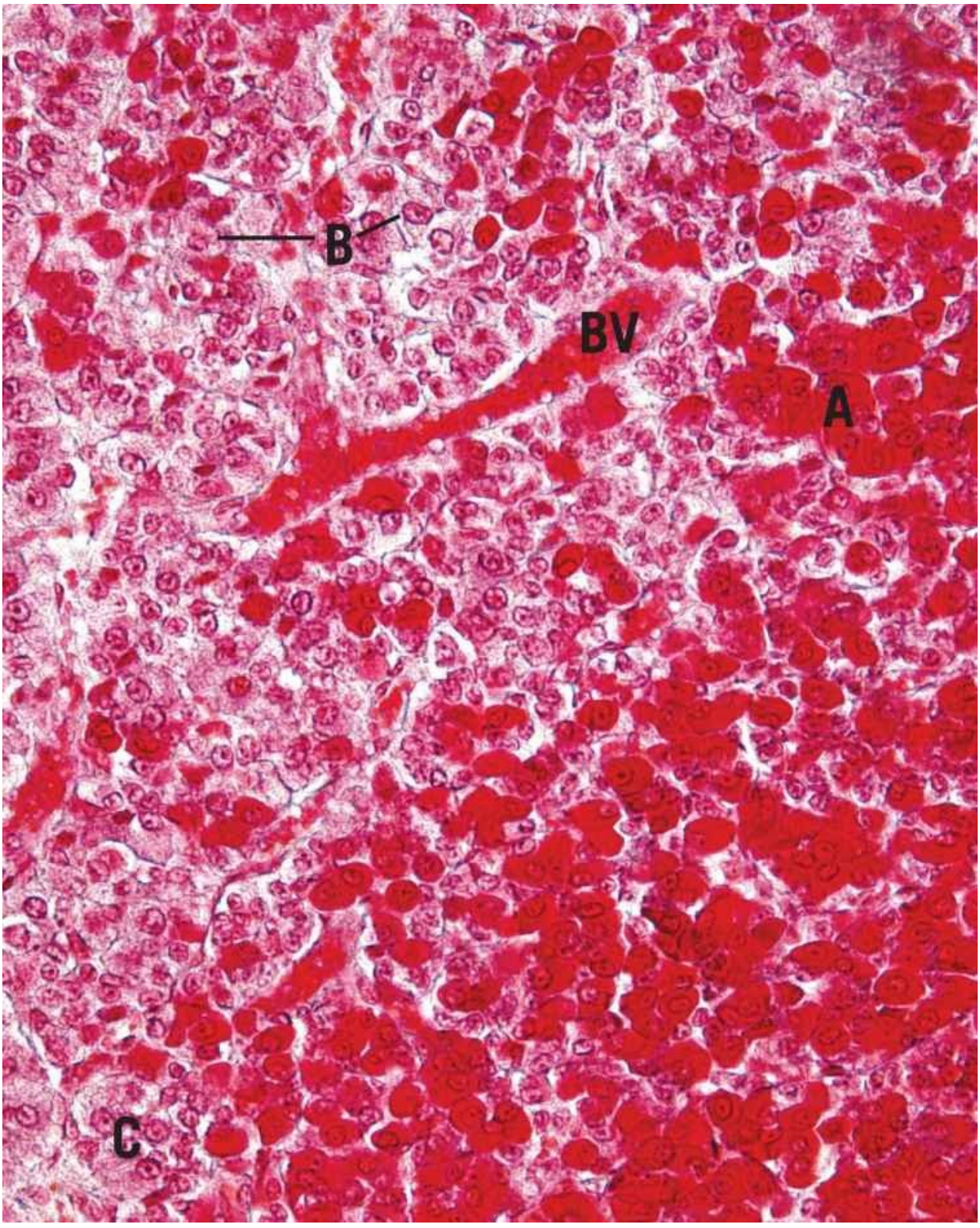

FIGURE 1

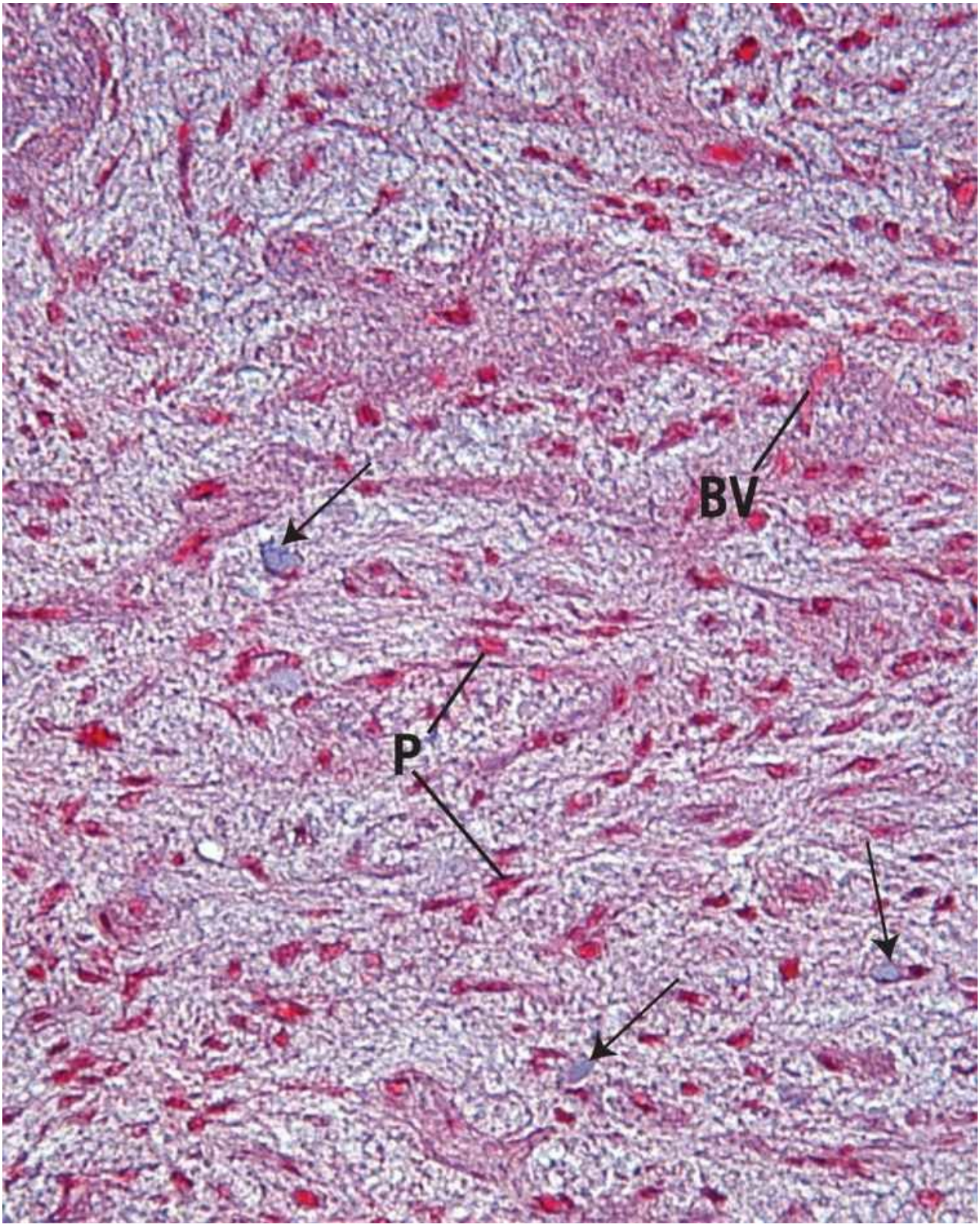

FIGURE 2

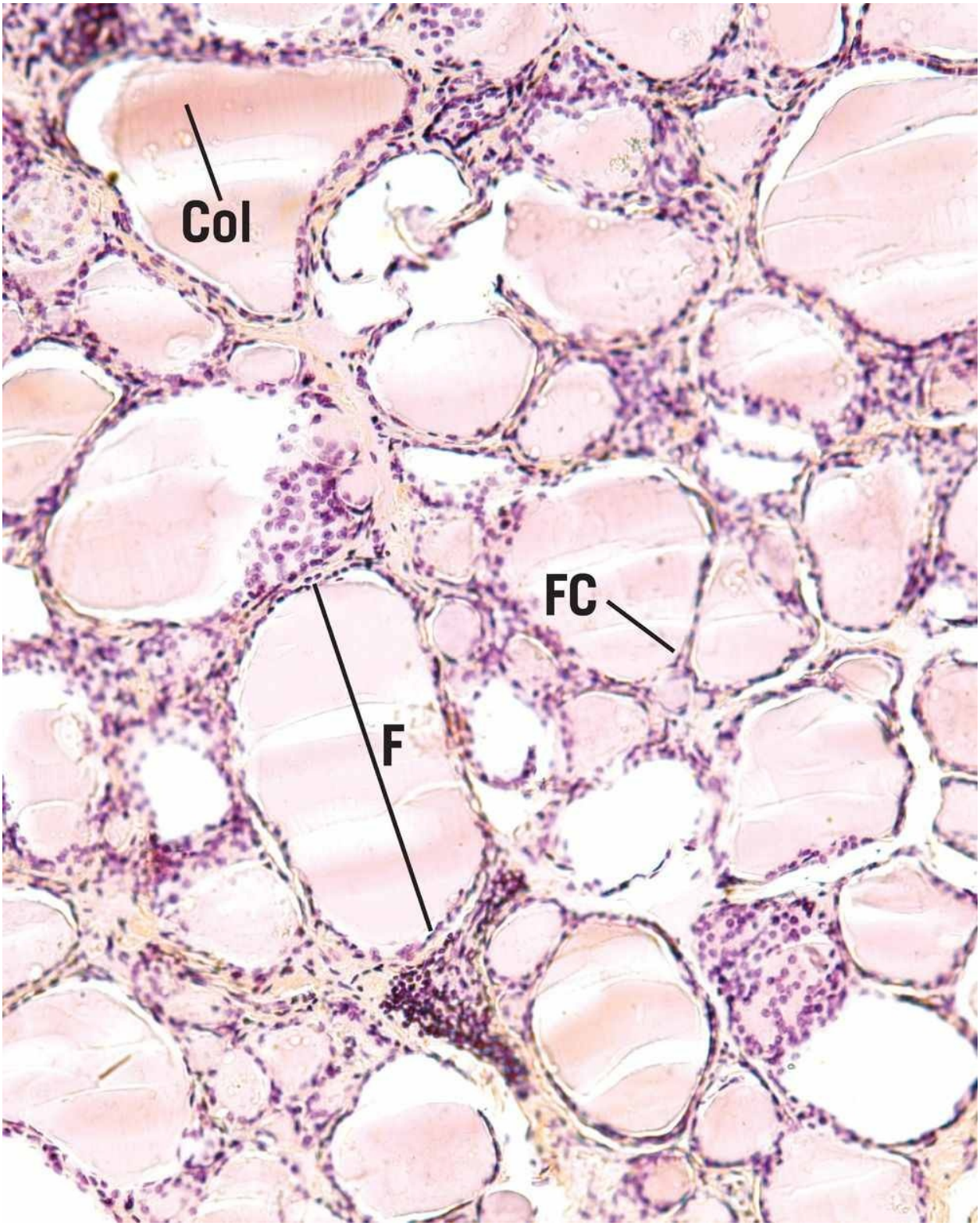

FIGURE 3

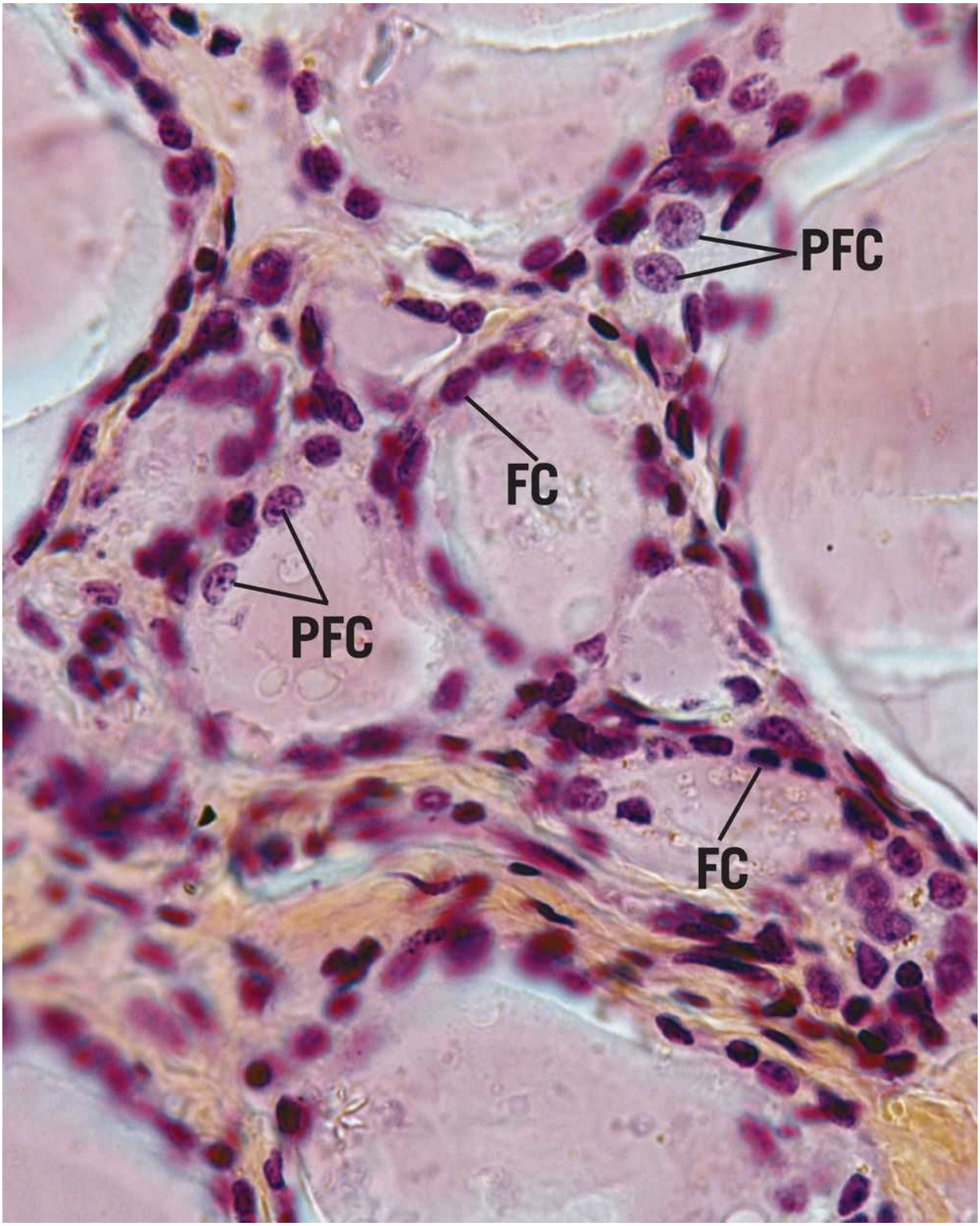

FIGURE 4

REVIEW PLATE 10-2

FIGURE 1 Parathyroid gland. Human. Paraffin section. ×540.

Note that the smaller **chief cells** (CC) are crowded together, whereas the **oxyphil cells** (OC) that are equally as crowded together appear to be more loosely arranged due to their larger cytoplasm.

FIGURE 2 Suprarenal gland. Cortex. Human. Paraffin section. ×132.

Observe the collagenous connective tissue **capsule** (Ca) that invests the **zona glomerulosa** (ZG) of the suprarenal cortex. Note that the cells of the zona glomerulosa are arranged in a spherical configuration, whereas the cells of the **zona fasciculata** (ZF) are arranged in vertical columns.

FIGURE 3 Suprarenal gland. Medulla. Human. Paraffin section. ×132.

This is the medulla of the suprarenal gland displaying its rich **vascular supply** (BV) as well as the numerous clusters of **chromaffin cells** (ChC) that populate the medulla.

FIGURE 4 Pineal gland. Human. Paraffin section. ×270.

Note that two types of cells present in the pineal gland, the **pinealocytes** (Pi), whose nuclei are larger and lighter staining than those of the **neuroglia** (Ng). **Brain sand** (BS) occupies some of the intercellular spaces of the pineal gland.

KEY

Ca	capsule	**CC**	chief cell	**Pi**	pinealocyte
BS	brain sand	**ChC**	chromaffin cell	**ZF**	zona fasciculata
BV	vascular supply (blood vessel)	**Ng**	neuroglial cell	**ZG**	zona glomerulosa
		OC	oxyphil cell		

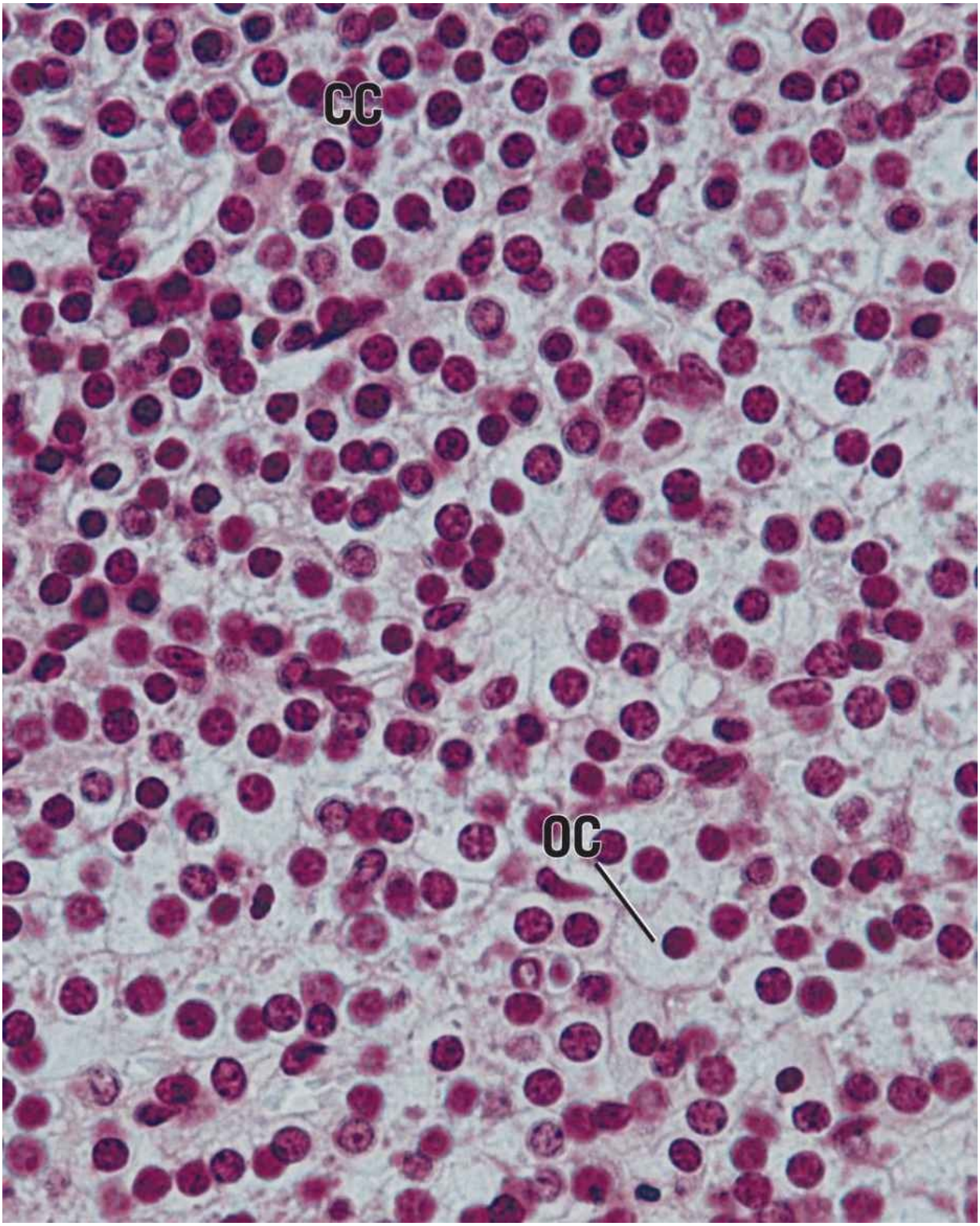

FIGURE 1

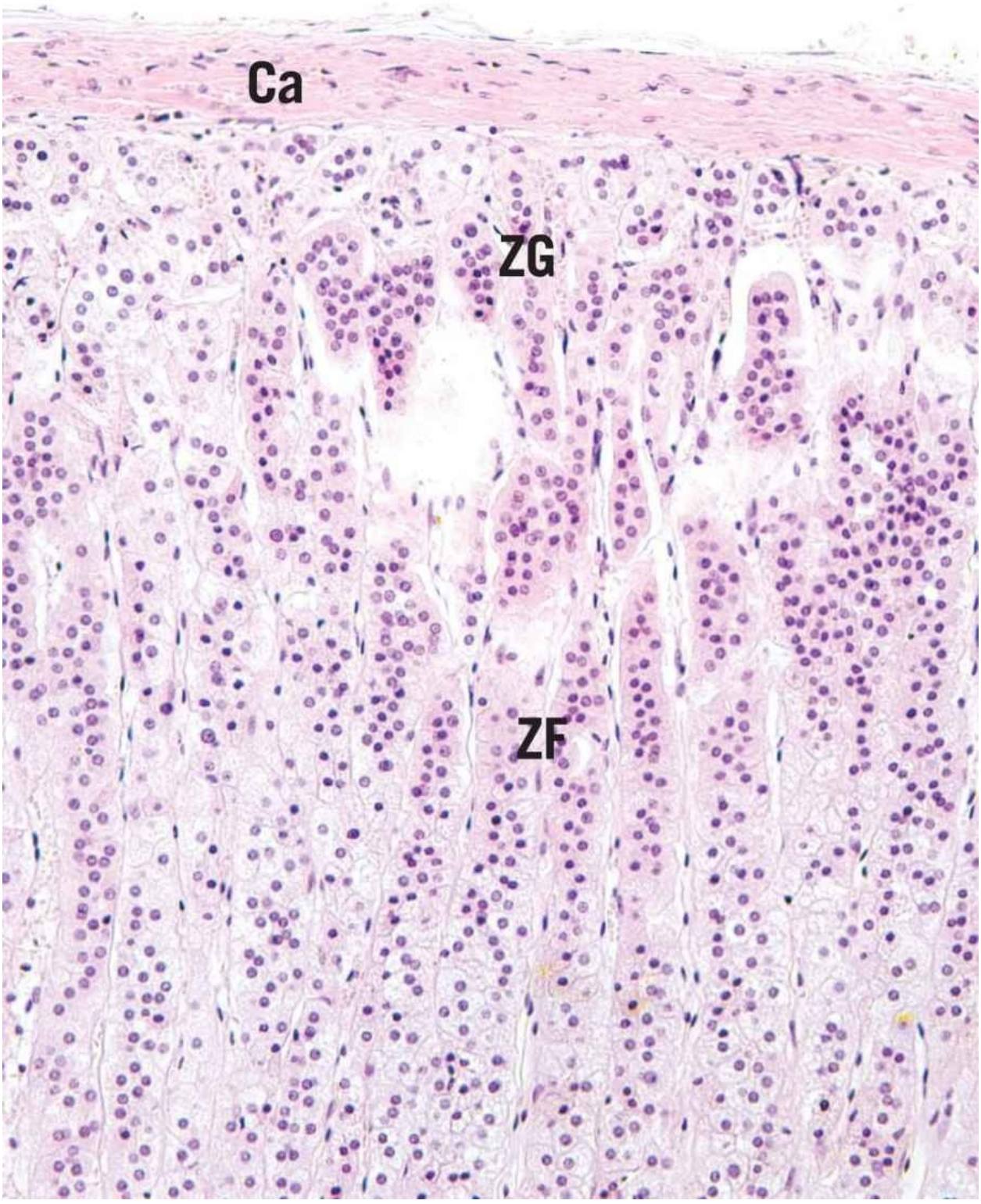

FIGURE 2

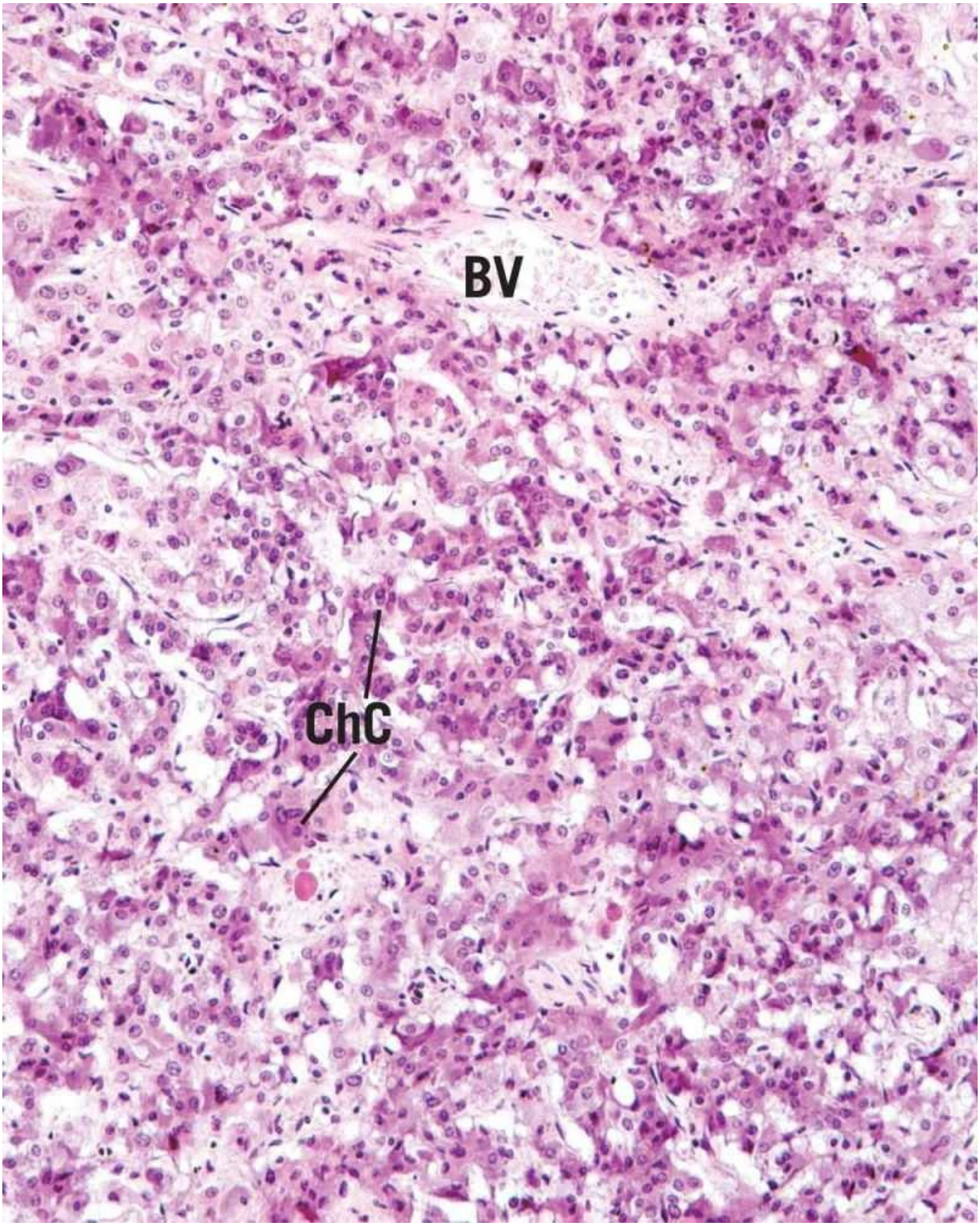

FIGURE 3

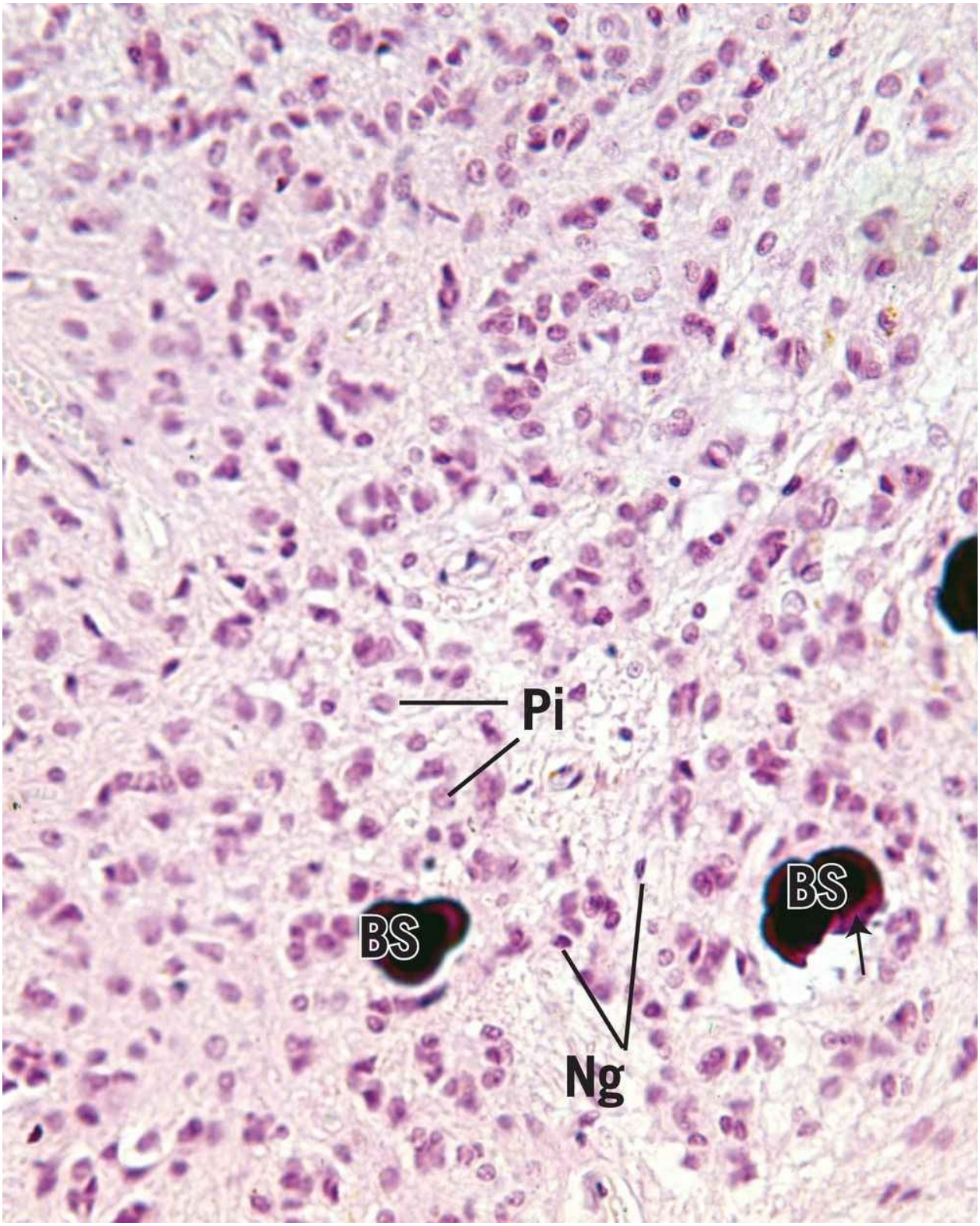

FIGURE 4

Summary of Histological Organization

Endocrine glands are characterized by the absence of ducts and the presence of a rich vascular network. The parenchymal cells of endocrine glands are usually arranged in short **cords**, **follicles**, or **clusters**, although other arrangements are also common.

I. PITUITARY GLAND

The **pituitary gland** is invested by a **connective tissue capsule**. The gland is subdivided into four component parts.

A. Pars Anterior

1. Chromophils

a. *Acidophils*

Stain pink with hematoxylin and eosin. They are found mostly in the center of the pars anterior.

b. *Basophils*

Stain darker than acidophils with hematoxylin and eosin. They are more frequently found at the periphery of the pars anterior.

2. Chromophobes

Chromophobes are smaller cells whose cytoplasm is not granular and has very little affinity for stain. They may be recognized as clusters of nuclei throughout the pars anterior.

B. Pars Intermedia

The **pars intermedia** is rudimentary in man. Small basophils are present, as well as **colloid**-filled **follicles**.

C. Pars Nervosa and Infundibular Stalk

These have the appearance of nervous tissue. The cells of the **pars nervosa** are **pituicytes**, resembling neuroglial cells. They probably support the **unmyelinated nerve fibers**, whose terminal portions are expanded, since they store **neurosecretions** within the pars nervosa. These expanded terminal regions are known as **Herring bodies**.

D. Pars Tuberalis

The **pars tuberalis** is composed of **cuboidal cells** arranged in cords. They may form small colloid-filled **follicles**.

II. THYROID GLAND

A. Capsule

The **capsule** of the thyroid gland consists of a thin **collagenous connective tissue** from which **septa** extend into the substance of the gland, subdividing it into lobules.

B. Parenchymal Cells

The **parenchymal cells** of the thyroid gland form **colloid**-filled **follicles** composed of:

- **follicular cells** (simple cuboidal epithelium) and
- **parafollicular cells** (clear cells) located at the periphery of the follicles.

C. Connective Tissue

Slender connective tissue elements support a rich vascular supply.

III. PARATHYROID GLAND

A. Capsule

The gland is invested by a slender collagenous connective tissue **capsule** from

which **septa** arise to penetrate the substance of the gland.

B. Parenchymal Cells

1. Chief Cells

Chief cells are numerous, small cells with large nuclei that form cords.

2. Oxyphils

Oxyphils are larger, acidophilic, and much fewer in number than chief cells.

C. Connective Tissue

Collagenous connective tissue **septa** as well as slender **reticular fibers** support a rich vascular supply. **Fatty infiltration** is common in older individuals.

IV. SUPRARENAL GLAND

The **suprarenal gland** is invested by a collagenous connective tissue **capsule**. The gland is subdivided into a **cortex** and a **medulla**.

A. Cortex

The **cortex** is divided into three concentric zones: **zona glomerulosa**, **zona fasciculata**, and **zona reticularis**.

1. Zona Glomerulosa

The **zona glomerulosa** is immediately deep to the capsule. It consists of columnar cells arranged in arches and spherical clusters.

2. Zona Fasciculata

The thickest zone of the cortex is the **zona fasciculata**. The more or less cuboidal cells (**spongiocytes**) are arranged in long, parallel cords. **Spongiocytes** appear highly vacuolated except for those of the deepest region, which are smaller and much less vacuolated.

3. Zona Reticularis

The innermost zone of the cortex is the **zona reticularis**. It is composed of small, dark cells arranged in irregularly anastomosing cords. The intervening

capillaries are enlarged.

B. Medulla

The **medulla** is small in humans and is composed of large, granule-containing **chromaffin cells** arranged in short cords. Additionally, large autonomic ganglion cells are also present. A characteristic of the medulla is the presence of large veins.

V. PINEAL BODY

A. Capsule

The **capsule**, derived from **pia mater**, is thin collagenous connective tissue. **Septa** derived from the capsule divide the pineal body into incomplete lobules.

B. Parenchymal Cells

1. Pinealocytes

Pinealocytes are recognized by the large size of their nuclei.

2. Neuroglial Cells

Neuroglial cells possess smaller, denser nuclei than the pinealocytes.

C. Brain Sand

Characteristic of the pineal body are the calcified accretions in the intercellular spaces, known as **brain sand** or **corpora arenacea**.

CHAPTER 11

INTEGUMENT

CHAPTER OUTLINE

GRAPHICS

Graphic 11-1	Skin and Its Derivatives p. 304
Graphic 11-2	Hair, Sweat Glands, and Sebaceous Glands p. 305

TABLES

Table 11-1	Characteristics of Thick and Thin Skin p. 297
Table 11-2	Nonkeratinocytes of the Epidermis p. 299

PLATES

Plate 11-1	Thick Skin p. 306
Figure 1	Thick skin
Figure 2	Thick skin
Figure 3	Thick skin
Figure 4	Thick skin
Plate 11-2	Thin Skin p. 308
Figure 1	Thin skin. Human
Figure 2	Thin skin. Human
Figure 3	Thin skin. Human
Plate 11-3	Hair Follicles and Associated Structures, Sweat Glands p. 310
Figure 1	Hair follicle. Human l.s.
Figure 2	Hair follicle. Human x.s.
Figure 3	Sebaceous gland. Human
Figure 4	Sweat gland
Plate 11-4	Nail, Pacinian and Meissner's Corpuscles p. 312
Figure 1	Fingernail l.s.
Figure 2	Fingernail x.s.
Figure 3	Meissner's corpuscle
Figure 4	Pacinian corpuscle
Plate 11-5	Sweat Gland, Electron Microscopy (EM) p. 314
Figure 1	Sweat gland. Human (EM) x.s.
Review Plate 11-1 p. 316	
Figure 1	Thick skin. Human. Paraffin section
Figure 2	Thick skin. Human. Paraffin section
Figure 3	Human glabrous skin (thin skin). Paraffin section
Figure 4	Human glabrous skin (thin skin). Paraffin section
Review Plate 11-2 p. 318	
Figure 1	Eccrine sweat gland. Human glabrous skin (thin skin). Paraffin section
Figure 2	Sebaceous gland. Human glabrous skin (thin skin). Paraffin section

The integument, the largest and heaviest organ of the body, is composed of skin and its various derivatives, including sebaceous glands, sweat glands, hair, and nails. The skin covers the entire body and is continuous with the mucous membranes at the lips, at the anus, in the nose, at the leading edges of the eyelids, and at the external orifices of the urogenital system. Some of the many functions of skin include protection against physical, chemical, and biologic assaults; providing a waterproof barrier; absorbing ultraviolet radiation for both

vitamin D synthesis and protection; excretion (i.e., sweat) and thermoregulation; monitoring the external milieu via its various nerve endings; and immunologic defense of the body.

Skin

Skin is composed of a superficial **stratified squamous keratinized epithelium** known as the **epidermis** and of a deeper dense irregular collagenous connective tissue layer, the **dermis** (see Graphic 11-1).

- The epidermis and dermis interdigitate with each other by the formation of **epidermal ridges** and **dermal ridges (dermal papillae)**, where the two are separated by a basement membrane.
    - Frequently, a dermal ridge is subdivided into two secondary dermal ridges with an intervening interpapillary peg from the epidermis.
- Evidence of this interdigitation is the ridges on the finger tips that imprint as fingerprints.

Interposed between skin and deeper structures is a fascial sheath known as the hypodermis, which is *not* a part of skin. Skin can be classified as **thick skin**, as on the sole of the foot and the palm of the hand, or **thin skin** (**glabrous skin**) as over the remainder of the body. Since it is the thickness of the epidermis that is usually obvious when viewed with the microscope, the epidermis of thick skin is presented here. The epidermis of skin can be thick (about 0.5 mm in thickness), as on the sole of the foot and the palm of the hand, or thin (about 0.1 to 0.15 mm in thickness), as over the remainder of the body (see Table 11-1). The epidermis of thick skin has five well-developed layers: stratum basale, stratum spinosum, stratum granulosum, stratum lucidum, and stratum corneum. **Thin skin** has three layers since the stratum granulosum and stratum lucidum are absent as well-defined layers. However, individual cells of the two absent layers are present even in thin skin.

Table 11-1 Characteristics of Thick and Thin Skin

Cellular Strata *(Superficial to deepest)*	Thick Skin	Thin Skin
Epidermis	Is a stratified squamous keratinized epithelium derived from ectoderm. Cells of the epidermis consist of four cell types: keratinocytes, melanocytes, Langerhans cells, and Merkel cells.	
Stratum corneum *(cornified cell layer)*	Composed of several layers of dead, anucleated, flattened keratinocytes (squames) that are being sloughed from the surface. As many as 50 layers of keratinocytes are located in the thickest skin (e.g., sole of the foot).	Only about five or so layers of keratinocytes (squames) comprise this layer in the thinnest skin (e.g., eyelids).
Stratum lucidum *(clear cell layer)*	Poorly stained keratinocytes filled with keratin compose this thin, well-defined layer. Organelles and nuclei are absent.	Layer is absent but individual cells of the layer are probably present.
Stratum granulosum *(granular cell layer)*	Only three to five layers thick with polygonal-shaped nucleated keratinocytes with a normal complement of organelles as well as keratohyalin and membrane-coating granules	Layer is absent but individual cells of the layer are probably present.
Stratum spinosum *(prickle cell layer)*	This thickest layer is composed of mitotically active and maturing polygonal keratinocytes (prickle cells) that interdigitate with one another via projections (intercellular bridges) that are attached to each other by desmosomes. The cytoplasm is rich in tonofilaments, organelles, and membrane-coating granules. Langerhans cells are present in this layer.	This stratum is the same as in thick skin but the number of layers is reduced.
Stratum basale *(stratum germinativum)*	This deepest stratum is composed of a single layer of mitotically active tall cuboidal keratinocytes that are in contact with the basal lamina. Keratinocytes of the more superficial strata originate from this layer and eventually migrate to the surface where they are sloughed. Melanocytes and Merkel cells are also present in this layer.	This layer is the same in thin skin as in thick skin.
Dermis	Located deep to the epidermis, and separated from it by a basement membrane, the dermis is derived from mesoderm and is composed mostly of dense irregular collagenous connective tissue. It contains capillaries, nerves, sensory organs, hair follicles, sweat and sebaceous glands, and arrector pili muscles. It is divided into two layers: a superficial papillary layer and a deeper reticular layer.	
Papillary layer	Is comprised of loose connective tissue containing, capillary loops, and terminals of mechanoreceptors. These dermal papillae interdigitate with the epidermal ridges of the epidermis. These interdigitations are very prominent in thick skin.	The papillary layer is comprised of the same loose connective tissue as in thick skin. However, its volume is much reduced. The depth of the dermal/epidermal interdigitations is also greatly reduced.
Reticular layer	Is composed of dense irregular collagenous connective tissue containing the usual array of connective tissue elements, including cells, blood, and lymphatic vessels Sweat glands and cutaneous nerves are also present, and their branches extend into the papillary layer and into the epidermis.	Same as in thick skin with the addition of sebaceous glands and hair follicles along with their arrector pili muscles.

Epidermis of Thick Skin

The epidermis is composed of four cell types, keratinocytes, melanocytes, Langerhans cells, and Merkel cells. Approximately 95% of the cells of the

epidermis are keratinocytes, and it is their morphology that is responsible for the characteristics of the five layers. It is the keratinocytes that form the layers of the epidermis.

- The deepest layer, the **stratum basale** (formerly, **stratum germinativum**), is a single layer of cuboidal to columnar cells. These cells are responsible for cell renewal, via mitosis (usually at night), and are pushed surfaceward, giving rise to the thickest layer, the **stratum spinosum**. This layer is quite a few cell layers thick and is composed of polyhedral **prickle cells** characterized by numerous processes (intercellular bridges) that form desmosomes with processes of surrounding prickle cells. Cells of the stratum spinosum also display mitotic activity (also usually at night). These prickle cells also form **membrane-coating granules** (**Odland bodies**, **lamellar bodies**) whose lipid-rich content is composed of ceramides, phospholipids, and glycosphingolipids. The stratum basale and the stratum spinosum are frequently referred to as the **stratum Malpighi**, and their continued mitotic activity is responsible for the continuous migration of these cells into the next layer, known as the stratum granulosum.
- Cells of the **stratum granulosum** accumulate **keratohyalin granules**, which eventually overfill the cells, destroying their nuclei and organelles. These cells also continue to manufacture membrane-coating granules. Cells of the stratum granulosum contact each other via desmosomes and, in their superficial layers, also form claudin-containing **occluding junctions** with each other as well as with cells of the stratum lucidum (or, in the absence of the stratum lucidum, with the stratum corneum). In the superficial layers, cells of the stratum granulosum release the contents of their membrane-coating granules into the extracellular space. These cells no longer contain organelles or a nucleus and are considered to be dead having undergone **apoptosis**.
- The fourth epidermal layer, the **stratum lucidum**, is relatively thin and not always evident. Present only in the palm of the hand and the sole of the foot, it usually appears as a thin, translucent region, interposed between stratum granulosum and stratum corneum. The cells of the stratum lucidum have no nuclei or organelles, but contain tonofibrils (densely packed keratin filaments) and contain eleidin, a transformation product of keratohyalin.
- The surface-most layer is the **stratum corneum**, composed of preferentially arranged stacks of hulls of dead cells known as **squames**. The superficial layers of the stratum corneum are desquamated at the same rate as they are being replaced by the mitotic activity of the stratum basale and stratum

spinosum.

Recent investigations indicate that keratinocytes produce immunogenic molecules and are probably active in the immune process. Evidence also shows that these cells are capable of producing several interleukins, colony-stimulating factors, interferons, tumor necrosis factors, as well as platelet- and fibroblast-stimulating growth factors.

Nonkeratinocytes of the epidermis

There are three types of nonkeratinocytes in the epidermis: melanocytes, Langerhans cells, and Merkel cells (see Table 11-2).

- **Melanocytes**, derived from neural crest cells, are responsible for the manufacture of **melanin**, which is synthesized on specialized organelles called **melanosomes**. These melanocytes, the second most populous cell type in the epidermis, are interspersed among the keratinocytes of the stratum basale and are also present in hair follicles and the dermis. They possess long thin cytoplasmic processes that extend into the intercellular spaces between cells of the stratum spinosum (melanocytes are discussed in the section "Histophysiology").
- **Langerhans cells** (also known as **dendritic cells** because of their long processes) are derived from bone marrow and located mostly in the stratum spinosum, function as antigen-presenting cells in immune responses. The nucleus of these cells possesses numerous indentations, and their cytoplasm contain, in addition to the usual organelles, **Birbeck granules**, elongated vesicles whose end is ballooned. Langerhans cells do not make desmosomal contact with the cells of the stratum spinosum. They express **CD1a** surface marker and **MHC I**, **MHC II**, **Fc receptors for IgG**, **C3b receptors**, and the transmembrane protein **langerin** that is associated with Birbeck granules. Langerin and CD1a facilitate the immune defense against *Mycobacterium leprae*, the microorganism responsible for **leprosy**. Langerhans cells **phagocytose antigens** entering the epidermis, including nonprotein antigens. When they phagocytose an antigen, these cells migrate into a lymph vessel of the dermis to enter the paracortex of a nearby lymph node. Here, the Langerhans cells present their antigens to T cells to activate a **delayed-type hypersensitivity response**.
- **Merkel cells** are interspersed among the cells of the stratum basale and are most abundant in the fingertips. Afferent nerve terminals approximate these cells, forming **Merkel cell–neurite complexes** that are believed to function

as **mechanoreceptors** (touch receptors). There is some evidence that Merkel cells originate from neural crest and may have a neurosecretory function.

Table 11-2 Nonkeratinocytes of the Epidermis

Nonepithelial Cells	Origin	Location	Features	Function
Melanocytes	Derived from neural crest	Migrate into stratum basale during embryonic development; some remain undifferentiated even in adulthood (reserved to maintain melanocyte population). Do not form desmosomal contact with keratinocytes, but some may form hemidesmosomes with basal lamina	Melanocytes form long processes (dendrites) that pass into the stratum spinosum. They possess melanosomes within their cytoplasm where melanin is manufactured and form associations with several keratinocytes (epidermal–melanin unit). Their population is equal to ~3% of the epidermal population.	Melanocytes manufacture melanin pigment. Melanosomes located in the cytoplasm are activated to produce melanin (eumelanin in dark hair and pheomelanin in red and blond hair). Once melanosomes are filled with melanin, they travel up the dendrites and are released into the extracellular space. Keratinocytes of the stratum spinosum phagocytose these melanin-laden melanosomes. The melanosomes migrate to the nuclear region of the keratinocyte and form a protective umbrella, shielding the nucleus (and its chromosomes) from the ultraviolet rays of the sun. Soon the melanosomes are destroyed by keratinocyte lysosomes. UV rays increase melanin production, its darkening, and its endocytosis. Caucasians possess fewer melanosomes, which congregate around the nucleus, whereas in dark-skinned individuals, they are larger and dispersed throughout the cytoplasm. Melanosome destruction is at a slower pace in darker skin.
Langerhans cells	Derived from bone marrow	Mostly located in the stratum spinosum	Because they possess long processes, they are known as dendritic cells. Nucleus possesses many indentations. Cytoplasm contains Birbeck granules, elongated vesicles exhibiting a ballooned out terminus. They do not form desmosomal contact with keratinocytes.	Langerhans cells are antigen-presenting cells. These cells possess surface markers and receptors as well as langerin, a transmembrane protein associated with Birbeck granules. Some of these elements facilitate an immune response against the organism responsible for leprosy. Additionally, Langerhans cells phagocytose antigens that enter the epidermis and migrate to lymph vessels located in the dermis and from there into the paracortex of a lymph node to present these antigens to T cells, thereby activating a delayed-type hypersensitivity response.
Merkel cells	Probably derived from neural crest	Interspersed with keratinocytes of the stratum basale; they are most abundant in the fingertips	Merkel cells form complexes, known as Merkel discs, with terminals of afferent nerves.	Merkel cells function as mechanoreceptors (touch receptors) There is some evidence that they may also function as neurosecretory cells.

Thin skin differs from thick skin in that it has only three or four strata. Stratum lucidum is always absent in thin skin, whereas strata corneum, granulosum, and spinosum are greatly reduced in size. In fact, frequently only an incomplete layer of stratum granulosum is present.

Dermis

The **dermis** of the skin, lying directly deep to the epidermis is derived from mesoderm. It is composed of **dense irregular collagenous connective tissue** containing mostly type I collagen and numerous elastic fibers that assist in securing the skin to the underlying **hypodermis**. The dermis is subdivided into two layers:

- The loosely woven **papillary layer** (composed of primary and secondary dermal ridges), is a superficial region that interdigitates with the epidermal

ridges (and interpapillary pegs) of the epidermis.

- The **reticular layer** is deeper, coarser, and denser.
    - The interface between the papillary and reticular layers is indistinct.
- **Dermal ridges** (as well as secondary dermal ridges) display encapsulated nerve endings, such as **Meissner's corpuscles**, as well as capillary loops that bring nourishment to the avascular epidermis.

The deeper aspect of the epidermis houses **pacinian corpuscles**, **Ruffini's corpuscles**, and **Krause's end bulbs**. The first of these perceives pressure and vibrations, and the second reacts to tension placed on skin, whereas the function of the third one is not known, although some authors believe that they function as mechanoreceptors.

Derivatives of Skin

Derivatives of skin include hair, sebaceous glands, sweat glands, and nails (see Graphic 11-2). These structures originate from epidermal downgrowths into the dermis and hypodermis, while maintaining their connection to the outside.

- Each **hair**, composed of a shaft of cornified cells and a root contained within a hair follicle, is associated with a holocrine gland, known as the **sebaceous gland**, that secretes an oily **sebum** into the neck of the hair follicle.
    - A small bundle of smooth muscle cells, the **arrector pili muscle**, attaches to the hair follicle and, cradling the sebaceous gland, inserts into the superficial aspects of the skin. Since **thin skin** has hair follicles, it is also called **glabrous skin**, whereas thick skin is devoid of hair follicles.
- **Eccrine sweat glands** do not develop in association with hair follicles. These are simple coiled tubular glands whose secretory units produce sweat, which is delivered to the surface of the skin by long ducts.
    - **Myoepithelial cells** surround the secretory portion of these glands.
- **Apocrine sweat glands** are much larger than eccrine sweat glands, and they are associated with and drain into hair follicles of the axilla (armpit), areola of the mammary gland, and of the anus.
- **Nails** are cornified structures on the distal phalanx of each finger or toe. These horny plates lie on a nail bed and are bounded laterally by a nail wall.

- The **cuticle (eponychium)** lies over the **lunula**, an opaque, crescent-shaped area of the nail plate.
- The **hyponychium** is located beneath the free edge of the nail plate.

Histophysiology

I. KERATIN FORMATION

Cells of the stratum basale manufacture bundles of intermediate filaments, composed of **keratin 5** and **keratin 14**, known as **keratin filaments** (**tonofilaments**). As the stratum basale cells move into the next layer of the epidermis, the stratum spinosum, they continue to manufacture keratin, but instead of forming keratin 5 and keratin 14, they manufacture **keratin 1** and **keratin 10** and they surround these keratin fibers (still known as tonofilaments) by a material known as **keratohyalin** whose principal components are the histidine and cystine-rich proteins **filaggrin** and **trichohyalin**. As these **keratohyalin-enveloped tonofilaments** increase in quantity, they form larger and larger bundles of nonencapsulated **keratohyalin granules**. As the cells of the stratum granulosum enter apoptosis, the organelles—including the nucleus—of the cells are destroyed, and these dead cells are pushed into the stratum lucidum. Here these dead cells are completely filled with the keratohyalin granules, which are renamed **eleidin**. The cells of the stratum lucidum are pushed into the stratum corneum where the dead cells, known as **squames**, are said to be filled with **keratin**.

The keratohyalin-keratin complex of the squames becomes deposited on the internal aspect of the cell membrane, forming a **cornified cell envelope**. The cornified cell envelope is further buttressed by at least three proteins, **involucrin**, **loricrin**, and **small proline-rich protein**. The contents of the Odland bodies, released by cells of the stratum spinosum and stratum granulosum, form a **lipid envelope** that provides a waterproof barrier. The cornified cell envelope and the lipid envelope form a structure known as the **compound cornified cell envelope**.

The superficial layers of the stratum corneum are desquamated at the same rate as they are being replaced by the mitotic activity of the stratum basale and

stratum spinosum while maintaining the integrity of the compound cornified cell envelope.

II. MELANIN FORMATION

Melanin is synthesized by **melanocytes**, cells derived from neural crest cells. Although these cells are located in the stratum basale, they possess long processes that extend into the stratum spinosum. There are two types of melanin,

- **eumelanin**, a dark brown-to-black pigment composed of polymers of **hydroxyindole**, and
- **pheomelanin**, a red-to-rust-colored compound composed of **cysteinyl dopa** polymers.

The former is present in individuals with dark hair, and the latter is found in individuals with red and blond hair.

Both types of melanin are derived from the amino acid **tyrosine**, which is transported into specialized **tyrosinase-**containing vesicles derived from the trans-Golgi network, known as melanosomes. Within these oval (1.0 by 0.5 μm) melanosomes, tyrosinase converts tyrosine into 3,4-dihydroxyphenylalanine, which is transformed into dopaquinone and, eventually, into **melanin**. Although the activation of tyrosinase is due to the presence of **UV light**, the process requires the presence of the protein **microphthalmia-associated transcription factor** whose expression is dependent on **melanocyte-stimulating hormone**, produced by basophils of the pituitary gland.

Melanosomes pass to the tips of the melanocyte processes, where they are released into the extracellular space from which they are **endocytosed** by keratinocytes of the stratum spinosum. The endocytosed melanosomes migrate to the region of the nucleus of the keratinocyte and form a protective umbrella, shielding the nucleus (and its chromosomes) from the ultraviolet rays of the sun. Soon thereafter, **lysosomes** attack and destroy the melanosomes.

Ultraviolet rays not only increase the rates of darkening of melanin and endocytosis of melanosomes but also enhance tyrosinase activity and, thus, melanin production.

Fewer melanocytes are located on the insides of the thighs and undersides of the arms and face. However, skin pigmentation is related to the location of melanin rather than to the numbers of melanocytes. Melanosomes are fewer and congregate around the keratinocyte nucleus in whites, whereas in blacks they are larger and are more dispersed throughout the keratinocyte cytoplasm.

CLINICAL CONSIDERATIONS

Itching (Pruritus)

The sensation of itching is accompanied by an instinctive, almost irrepressible urge to scratch. There are many different causes of itching, some as simple as a fly walking on one's skin and moving the hair follicles or as serious as debilitating systemic conditions such as kidney failure or liver disease. If the itching is accompanied by a rash, then the probable cause is not the kidney or the liver. Parasitic infestations (mites, scabies, etc.), insect bites, plant toxins (such as poison oak and poison ivy), and drug allergies are usually accompanied by a rash and require medical intervention. If the itching is long term, the patient should seek the assistance of a physician. Pregnancy and cold, dry weather may also be contributing factors to itching.

Psoriasis vulgaris

Psoriasis vulgaris is a commonly occurring condition characterized by reddish patchy lesions on the skin with grayish sheen, located especially around the joints, the sacral region, the navel, and the scalp. This condition is produced by increased proliferation of keratinocytes and an acceleration of the cell cycle, resulting in an accumulation of cells in the stratum corneum but with an absence of a stratum granulosum and, frequently, the presence of lymphocytic infiltrates in the papillary layer. The condition is cyclic and is of unknown etiology.

This photomicrograph is of a patient suffering from psoriasis vulgaris. Note that the stratum spinosum and stratum corneum are thickened and that the stratum granulosum is absent. The papillary layer of the dermis displays an infiltration by lymphocytes. (Reprinted from Mills SE, et al., eds. Sternberg's Diagnostic Surgical Pathology, 6th ed. Philadelphia: Lippincott Williams & Wilkins, 2015. p. 7, with permission.)

Erythema multiforme

Patches of elevated red skin, frequently resembling a target, displaying a symmetrical distribution over the face and extremities, that occurs periodically, indicate the disorder erythema multiforme. It is most frequently due to herpes simplex infection. The condition is not usually accompanied by itching, although painful lesions (blisters) on the lips and buccal cavity are common occurrences. Usually, the condition resolves itself, but in more severe cases, medical intervention is indicated.

Warts

Warts are benign epidermal growths on the skin caused by papilloma viral infection of the keratinocytes. Warts are common in young children, in young adults, and in immunosuppressed patients.

Vitiligo

A condition in which the skin has paches of white areas due to the lack of pigmentation is known as vitiligo. The melanocytes of the affected region are destroyed in an autoimmune response. The condition may appear suddenly after a physical injury or as a consequence of sunburn. If the area affected has hair, as the hair grows, it will be white. Although there are no physical consequences to vitiligo, there may be psychological sequelae.

Malignancies of Skin

The three most common malignancies of skin are basal cell carcinoma, squamous cell carcinoma, and malignant melanoma.

Basal cell carcinoma, the most common human malignancy, develops in the stratum basale from damage caused by ultraviolet radiation. The foremost type of basal cell carcinoma is the **nodulocystic type** where small hyperchromatic cells form spherical nodules that are separated from the surrounding connective tissue elements of the dermis by narrow spaces. The most frequent site of basal cell carcinoma is on the nose, occurring as papules or nodules, which eventually craters. Surgery is usually 90% effective with no recurrence.

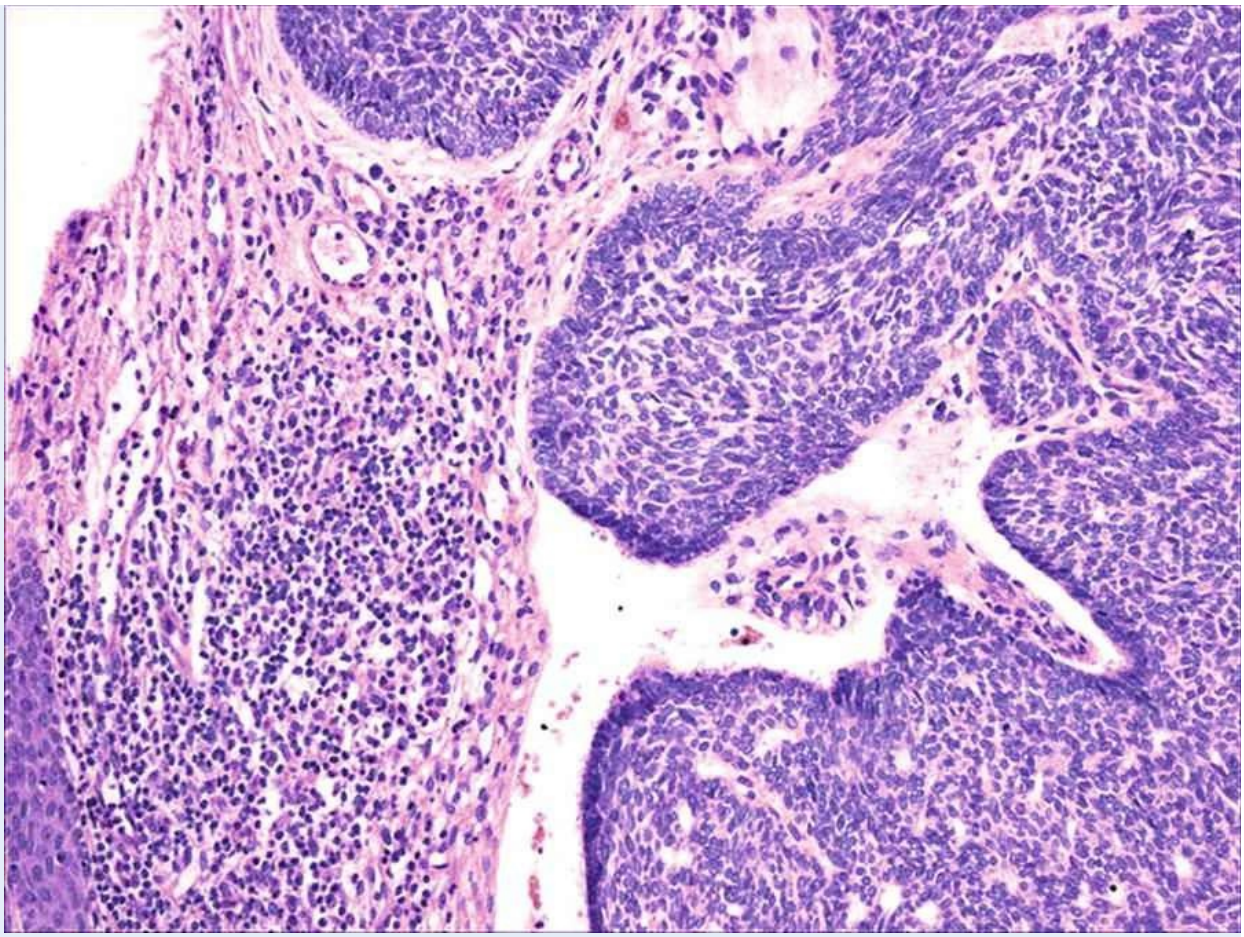

This photomicrograph is of a patient with basal cell carcinoma. Note that the lesion is composed of dark, dense basal cells that form rounded nodules that are separated from the dermal connective tissue by narrowed spaces. (Reprinted from Mills SE, et al., eds. Sternberg's Diagnostic Surgical Pathology, 6th ed. Philadelphia: Lippincott Williams & Wilkins, 2015. p. 53, with permission.)

Squamous cell carcinoma, the second most frequent skin malignancy, is invasive and metastatic. Its probable etiology is environmental factors, such as ultraviolet radiation and x-irradiation, as well as a variety of chemical carcinogens, including arsenic. The carcinoma originates in cells of the stratum spinosum and appears clinically as a hyperkeratotic, scaly plaque with deep invasion of underlying tissues, often accompanied by bleeding. Surgery is the treatment of choice.

Malignant melanoma may be a life-threatening malignancy. It develops in the epidermis where melanocytes become mitotically active and form a dysplastic nevus. It may then enter a **radial growth phase** where individual melanocytes invade the dermis, then enter the **vertical growth phase** where

they begin to form tumors in the dermis, and eventually become a full-fledged, **metastatic melanoma** whose cells eventually enter the lymphatic and circulatory system to metastasize to other organ systems.

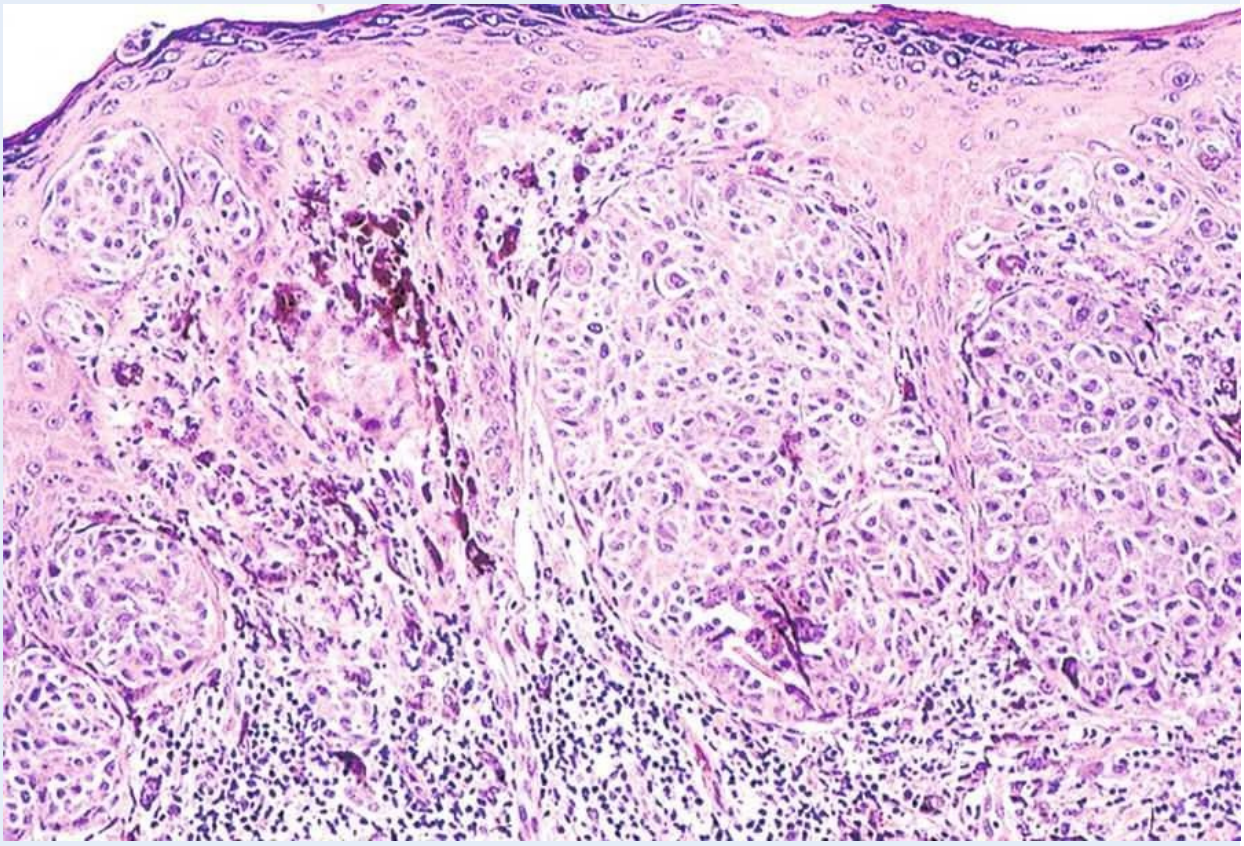

This photomicrograph is of a patient suffering from malignant melanoma. Note that the melanocytes are invading the dermis in large numbers, indicating that the melanoma is in the vertical growth phase. (Reprinted from Mills SE, et al., eds. Sternberg's Diagnostic Surgical Pathology, 6th ed. Philadelphia: Lippincott Williams & Wilkins, 2015. p. 102, with permission.)

GRAPHIC 11-1 Skin and Its Derivatives

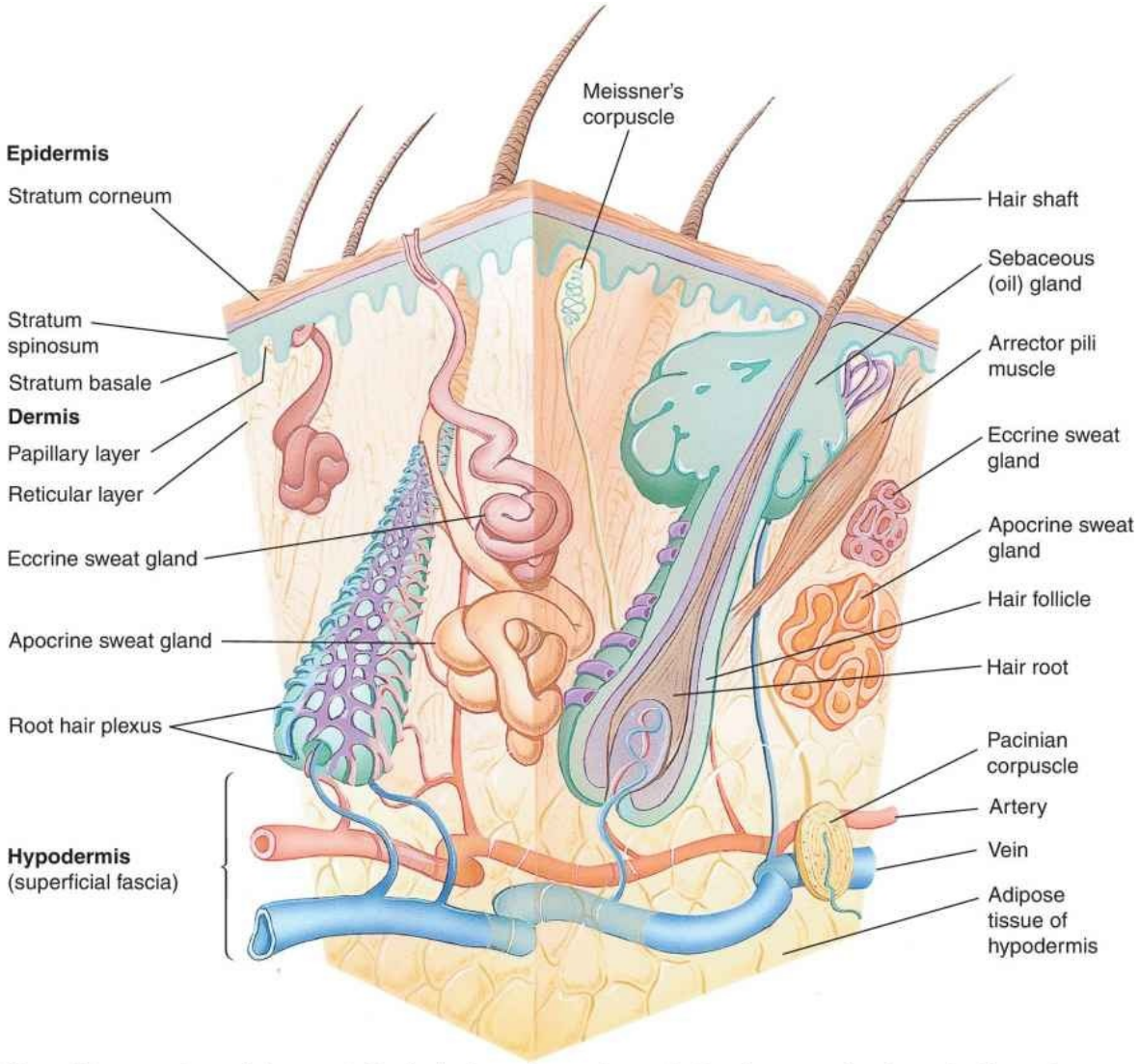

Skin and its appendages, **hair**, **sweat glands** (both **eccrine** and **apocrine**), **sebaceous glands**, and **nails**, are known as the **integument**. Skin may be **thick** or **thin**, depending on the thickness of its epidermis. Thick skin epidermis is composed of five distinct layers of **keratinocytes** (strata basale, spinosum, granulosum, lucidum, and corneum) interspersed with three additional cell types, **melanocytes**, **Merkel's cells**, and **Langerhans' cells**. Thin skin epidermis lacks strata granulosum and lucidum, although individual cells that constitute the absent layers are present.

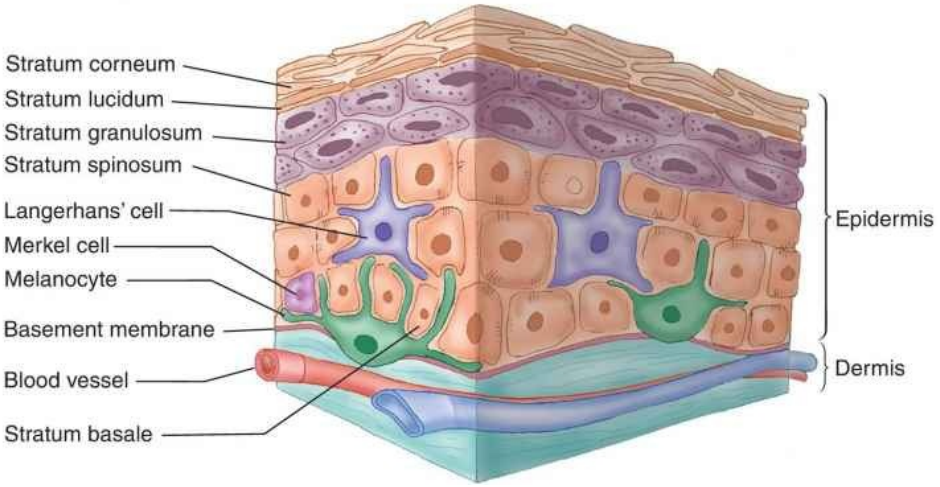

GRAPHIC 11-2 Hair, Sweat Glands, and Sebaceous Glands

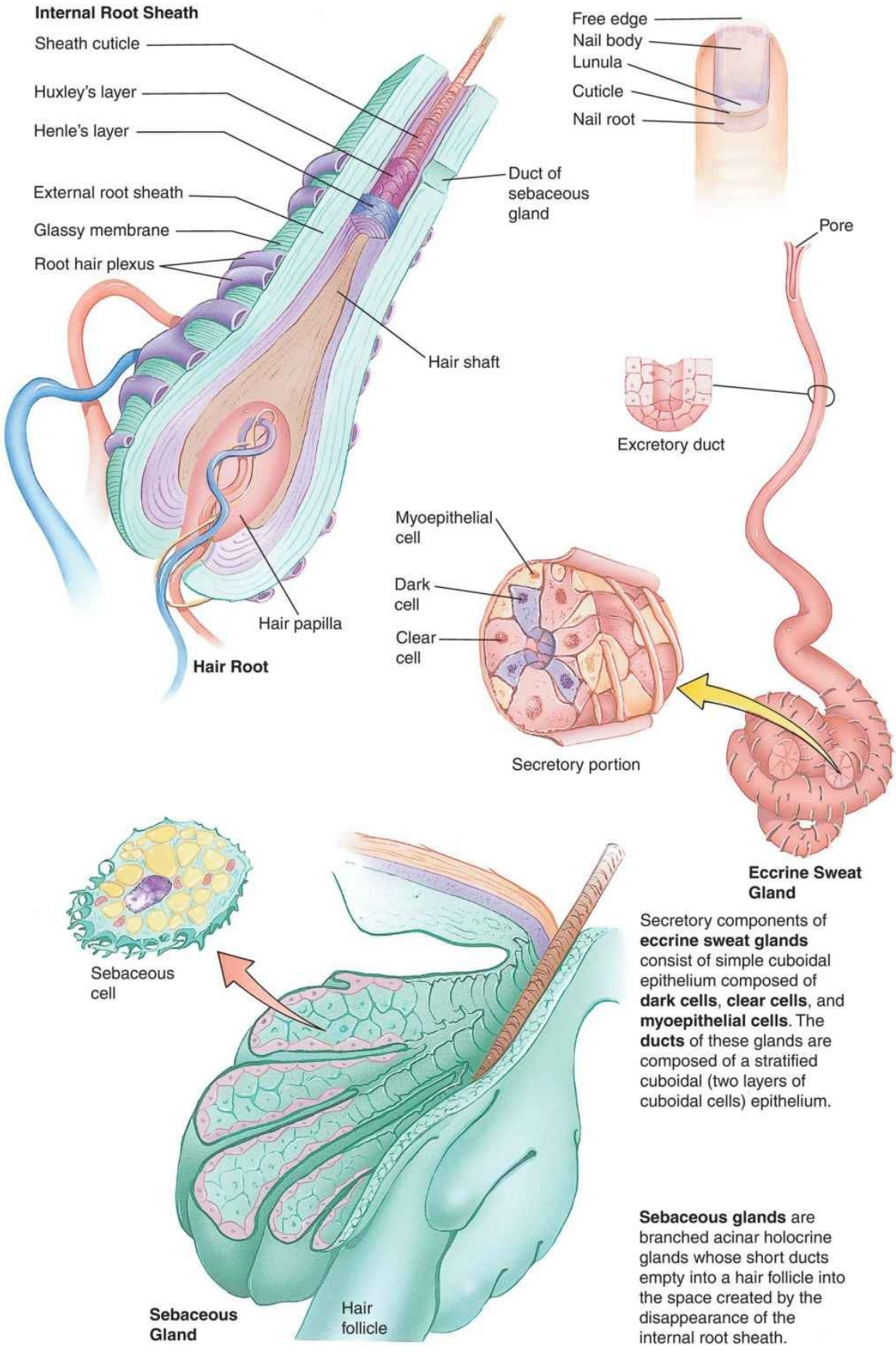

Secretory components of **eccrine sweat glands** consist of simple cuboidal epithelium composed of **dark cells**, **clear cells**, and **myoepithelial cells**. The **ducts** of these glands are composed of a stratified cuboidal (two layers of cuboidal cells) epithelium.

Sebaceous glands are branched acinar holocrine glands whose short ducts empty into a hair follicle into the space created by the disappearance of the internal root sheath.

PLATE 11-1 Thick Skin

FIGURE 1 Thick skin. Paraffin section. ×132.

Skin is composed of the superficial epidermis (E) and the deeper **dermis** (D). The interface of the two tissues is demarcated by **epidermal ridges** (ER) and **dermal ridges** (DR) (dermal papillae). Between successive epidermal ridges are the interpapillary pegs, which divide each dermal ridge into secondary dermal ridges. Note that in thick skin the keratinized layer, **stratum corneum** (SC), is highly developed. Observe also that the **duct** (d) of the sweat gland pierces the base of an epidermal ridge. The dermis of the skin is subdivided into two regions, a **papillary layer** (PL), composed of the looser, collagenous connective tissue of the dermal ridges, and the deeper, denser, collagenous connective tissue of the **reticular layer** (RL). **Blood vessels** (BV) from the reticular layer enter the dermal ridges.

FIGURE 2 Thick skin. Monkey. Plastic section. ×132.

This photomicrograph of thick skin presents a view similar to that in Figure 1. However, the layers of the epidermis (E) are much easier to delineate in this plastic section. Observe that the squames of the **stratum corneum** (SC) appear to lie directly on the **stratum granulosum** (SG), whose cells contain keratohyalin granules. The thickest layer of lining cells in the epidermis is the **stratum spinosum** (SS), whereas the **stratum basale** (SB) is only a single cell layer thick. The stratum lucidum is not evident, although a few transitional cells (*arrows*) may be identified. Note that the **secondary dermal ridges** (SDR), on either side of the **interpapillary peg** (IP), present **capillary loops** (CL). Regions similar to the *boxed areas* are presented in Figures 3 and 4 at higher magnification.

FIGURE 3 Thick skin. Monkey. Plastic section. ×540.

This is a higher magnification of a region similar to the *boxed area* in the

previous figure. The papillary layer (PL) of the dermis displays **nuclei** (N) of the various connective tissue cells, as well as the interface between the dermis and the **stratum basale** (SB). Observe that these cells are cuboidal to columnar in shape, and interspersed among them are occasional clear cells, probably inactive **melanocytes** (M), although it should be stressed that Merkel cells also appear as clear cells. Cells of the **stratum spinosum** (SS) are polyhedral in shape, possessing numerous intercellular bridges, which interdigitate with those of other cells, accounting for their spiny appearance.

FIGURE 4 Thick skin. Monkey. Plastic section. ×540.

This is a higher magnification of a region similar to the *boxed area* of Figure 2. Observe that as the cells of the stratum spinosum (SS) are being pushed surfaceward, they become somewhat flattened. As the cells reach the **stratum granulosum** (SG), they accumulate keratohyalin granules (*arrows*), which increase in number as the cells progress through this layer. Occasional transitional cells (*arrowheads*) of the poorly defined stratum lucidum may be observed, as well as the **squames** (S) of the **stratum corneum** (SC). *Inset*. **Thick skin**. **Paraffin section**. ×132. This photomicrograph displays the **stratum lucidum** (SL) to advantage. Note that this layer is between the **stratum granulosum** (SG) and **stratum corneum** (SC). Observe the **duct** (d) of a sweat gland.

KEY

BV	blood vessel	**IP**	interpapillary peg	**SG**	stratum granulosum
CL	capillary loop	**M**	melanocytes	**SB**	stratum basale
D	dermis	**N**	nucleus	**SS**	stratum spinosum
d	duct	**PL**	papillary layer	**S**	squames
DR	dermal ridges	**RL**	reticular layer	**SL**	stratum lucidum
E	epidermis	**SC**	stratum corneum		
ER	epidermal ridges	**SDR**	secondary dermal ridges		

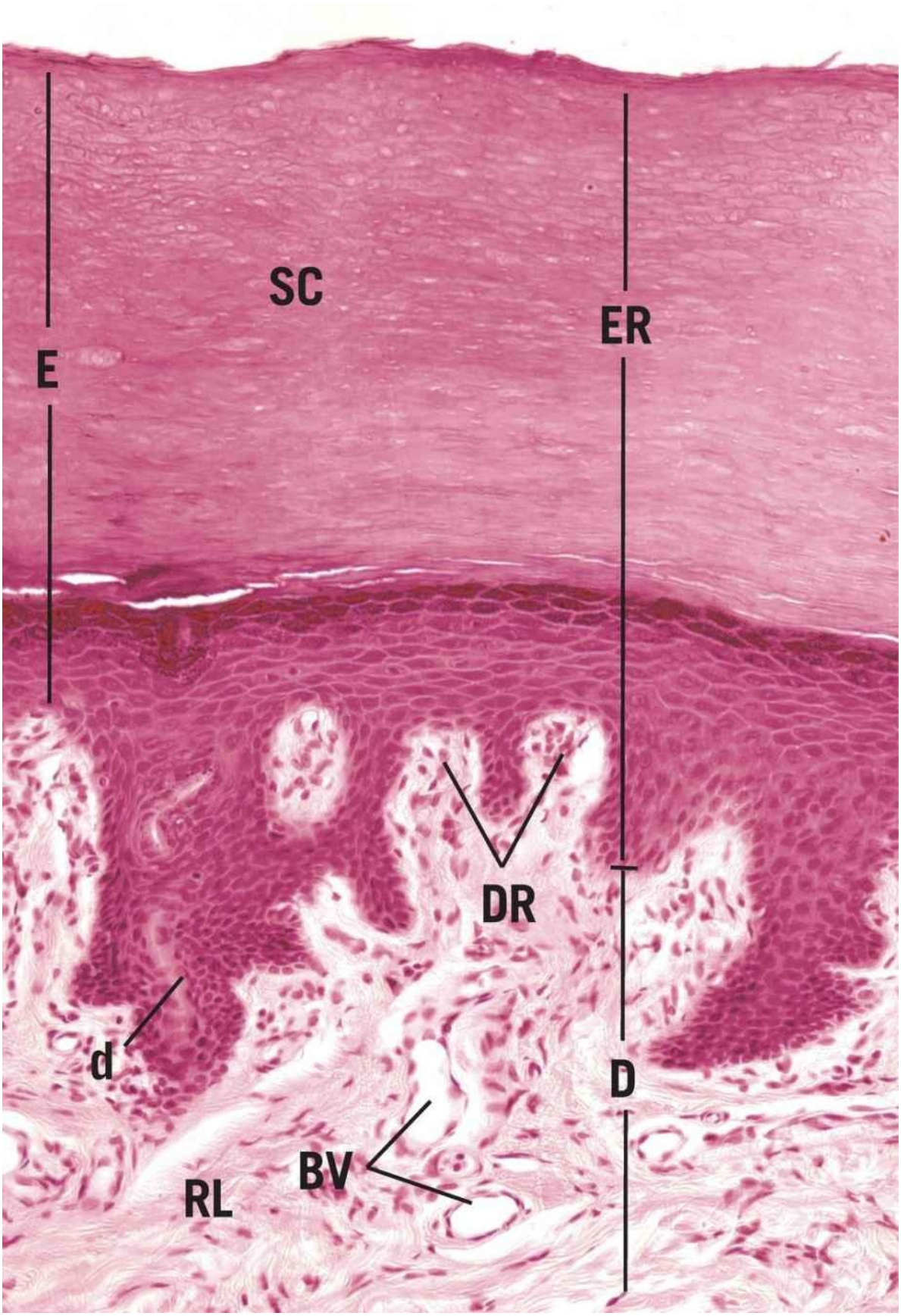
SC
E
ER
DR
d
D
BV
RL

FIGURE 1

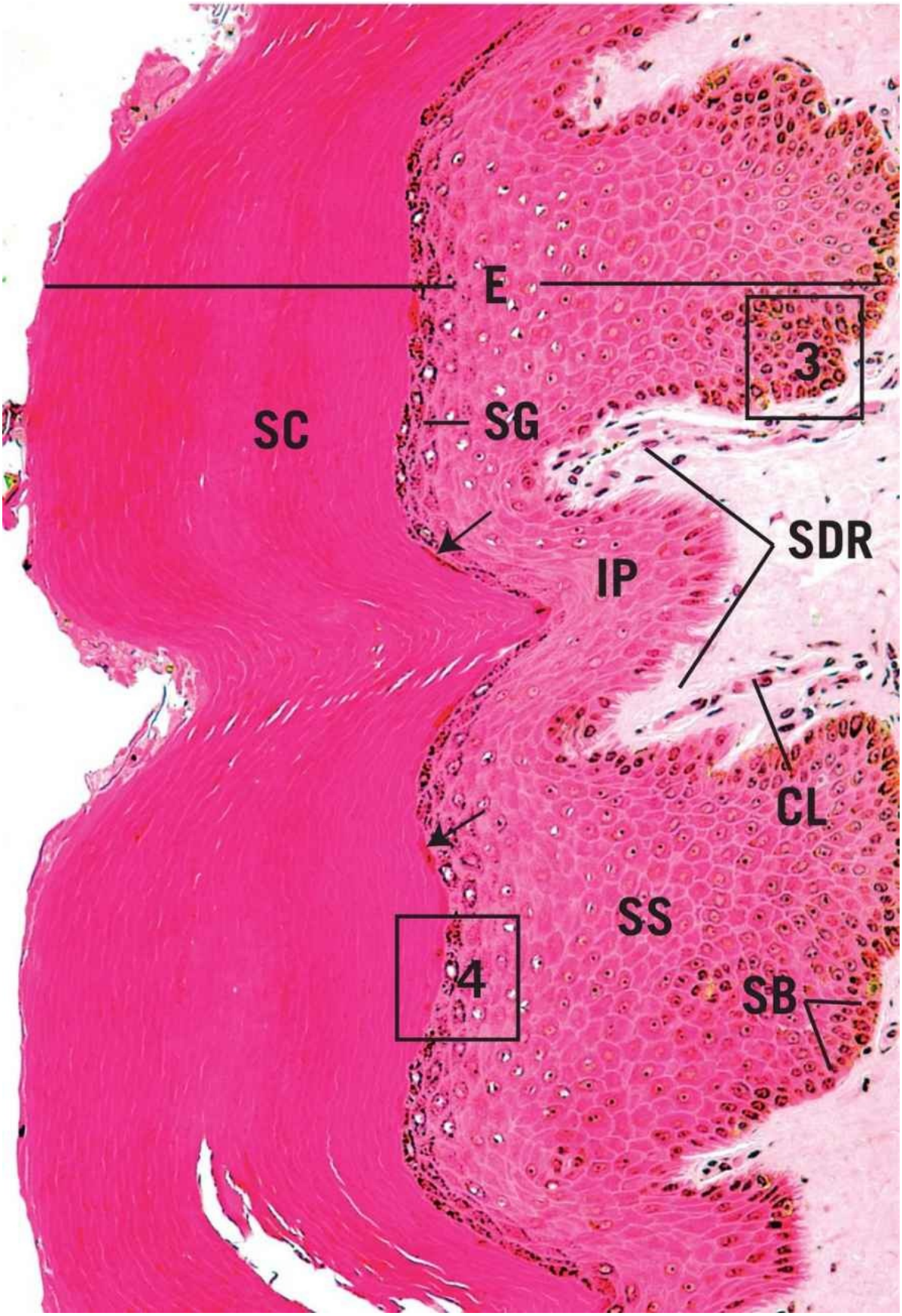
E
3
SC
SG
SDR
IP
CL
SS
4
SB

FIGURE 2

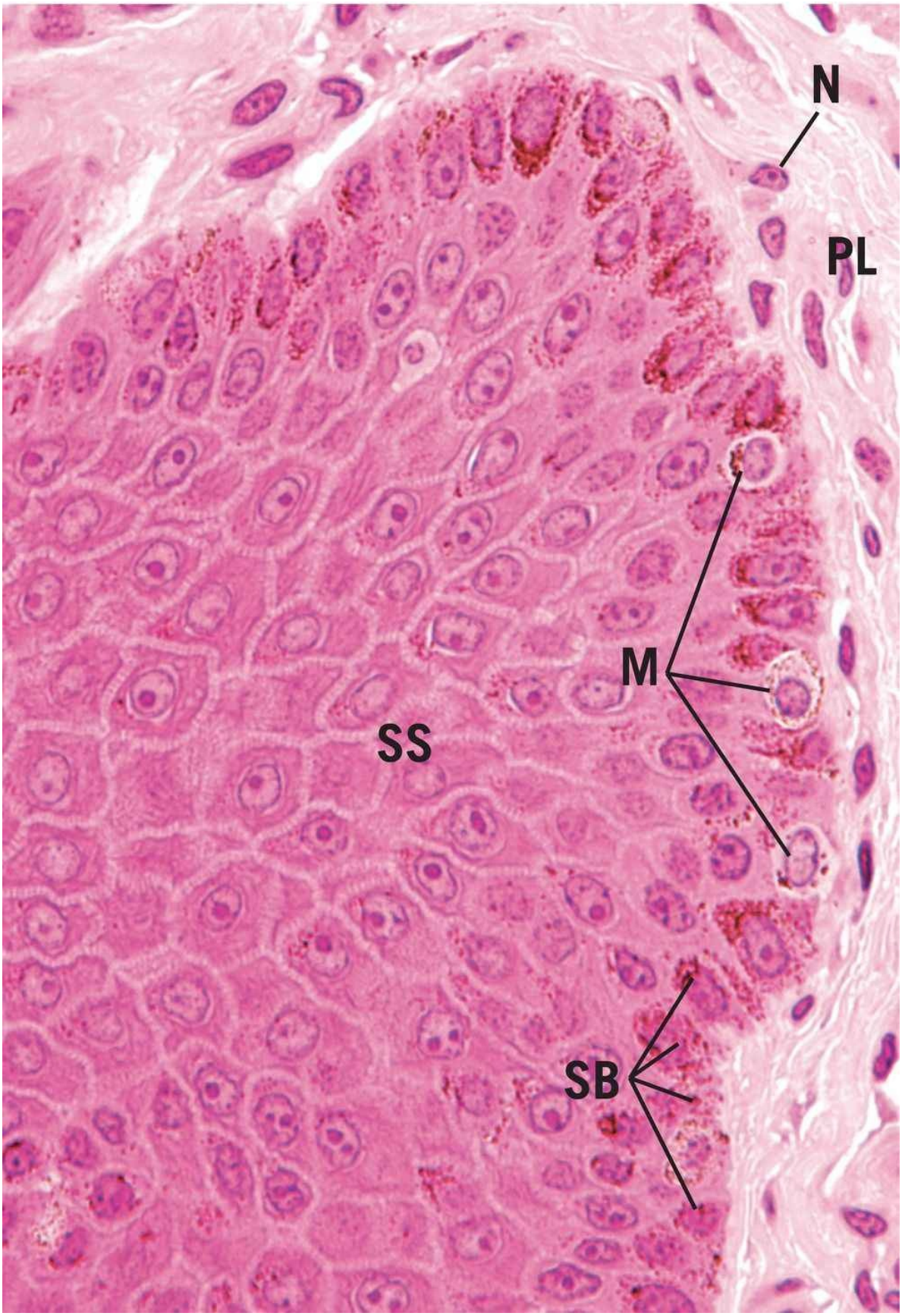
N
PL
M
SS
SB

FIGURE 3

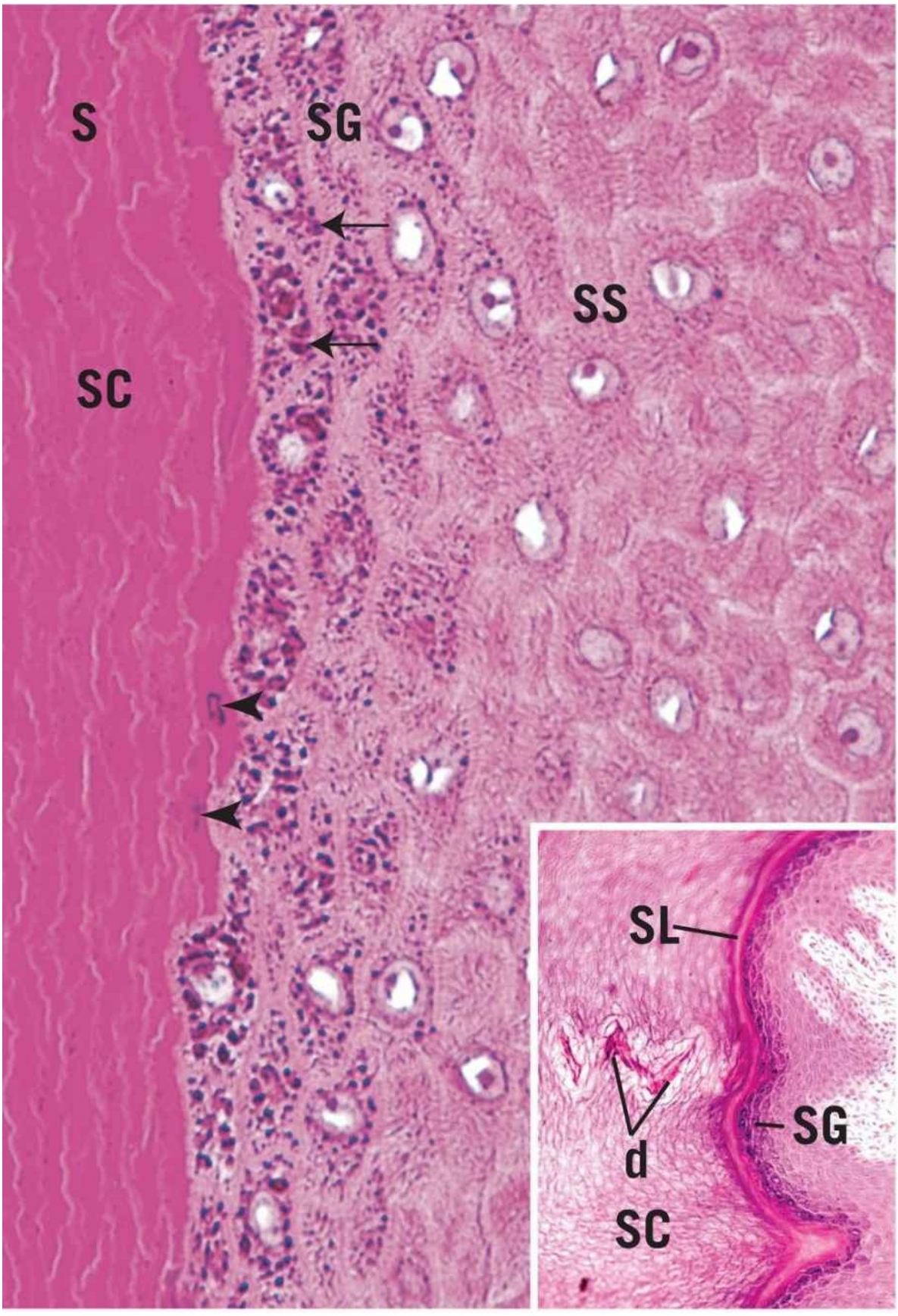
S
SG
SS
SC
SL
d
SG
SC

FIGURE 4

PLATE 11-2 Thin Skin

FIGURE 1 Thin skin. Human. Paraffin section. ×19.

Thin skin is composed of a very slender layer of epidermis (E) and the underlying **dermis** (D). Although thick skin has no hair follicles and sebaceous glands associated with it, most thin skin is richly endowed with both. Observe the **hair** (H) and the **hair follicles** (HF), whose expanded **bulb** (B) presents the connective tissue **papilla** (P). Much of the follicle is embedded beneath the skin in the superficial fascia, the fatty connective tissue layer known as the **hypodermis** (hD), which is not a part of the integument. **Sebaceous glands** (sG) secrete their sebum into short **ducts** (d), which empty into the lumen of the hair follicle. Smooth muscle bundles, **arrector pili muscle** (AP), cradle these glands, in passing from the hair follicle to the papillary layer of the dermis. **Sweat glands** (swG) are also present in the reticular layer of the dermis. A region similar to the *boxed area* is presented at a higher magnification in Figure 2.

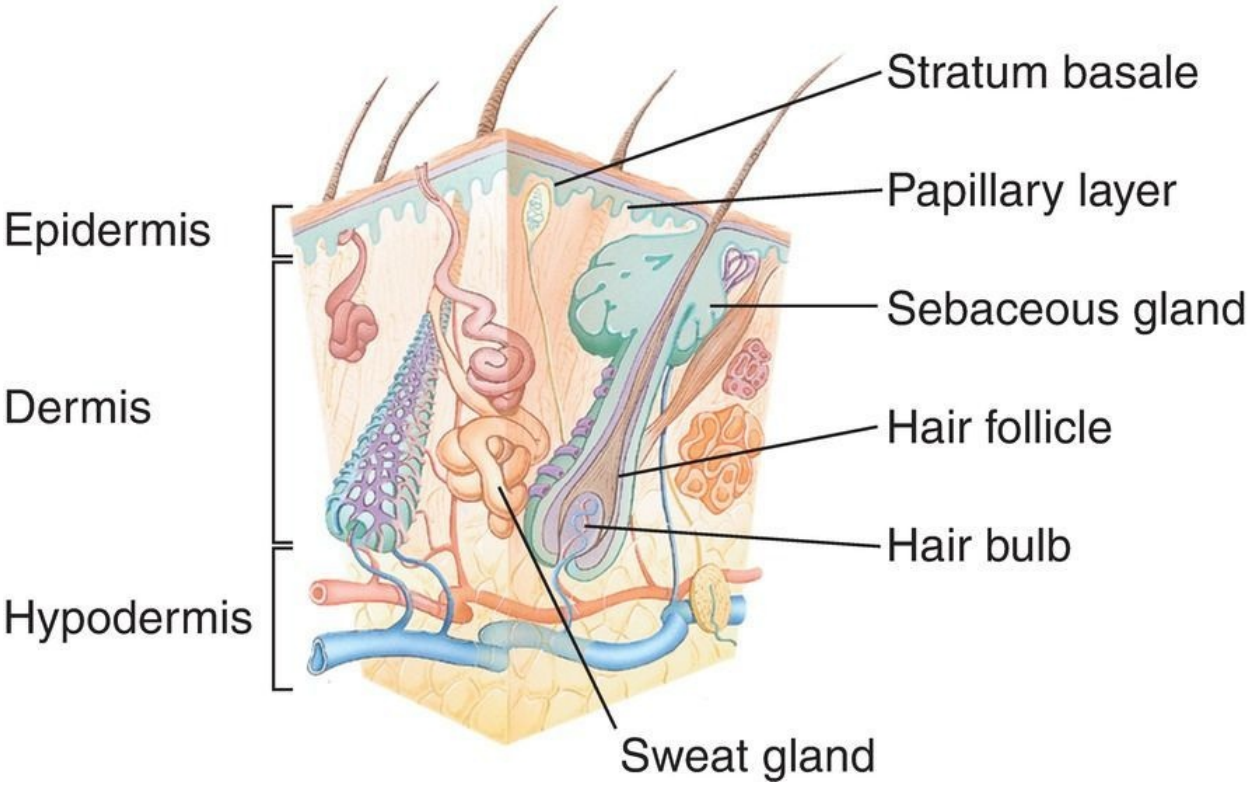

FIGURE 2 Thin skin. Human. Paraffin section. ×132.

This is a higher magnification of a region similar to the *boxed area* of the previous figure. Observe that the **epidermis** (E) is much thinner than that of thick skin and that the **stratum corneum** (SC) is significantly reduced. The epidermal ridges and **interpapillary pegs** (IP) are well represented in this photomicrograph. Note that the **papillary layer** (PL) of the dermis is composed of much finer bundles of **collagen fibers** (CF) than those of the dense irregular collagenous connective tissue of the **reticular layer** (RL). The dermis is quite vascular, as evidenced by the large number of **blood vessels** (BV) whose cross-sectional profiles are readily observed. The numerous **nuclei** (N) of the various connective tissue cells attest to the cellularity of the dermis. Note also the presence of the **arrector pili muscle** (AP), whose contraction elevates the hair and is responsible for the appearance of "goose bumps." The *boxed area* is presented at a higher magnification in the following figure.

FIGURE 3 Thin skin. Human. Paraffin section. ×270.

This photomicrograph is a higher magnification of the *boxed area* of Figure 2. Epidermis of thin skin possesses only three of four of the layers found in thick skin. The stratum basale (SB) is present as a single layer of cuboidal to columnar cells. Most of the epidermis is composed of the prickle cells of the **stratum spinosum** (SS), whereas stratum granulosum and stratum lucidum are not represented as complete layers. However, individual cells of stratum granulosum (*arrow*) and stratum lucidum are scattered at the interface of the stratum spinosum and **stratum corneum** (SC). The papillary layer of the **dermis** (D) is richly vascularized by **capillary loops** (CL), which penetrate the **secondary dermal ridges** (sDR). Observe that the **collagen fiber** (CF) bundles of the dermis become coarser as the distance from the epidermis increases.

KEY

AP	arrector pili muscle	**H**	hair	**SC**	stratum corneum
B	bulb	**hD**	hypodermis	**sDR**	secondary dermal ridges
BV	blood vessels	**HF**	hair follicles	**sG**	sebaceous glands
CF	collagen fibers	**IP**	interpapillary peg	**SB**	stratum basale
CL	capillary loops	**N**	nuclei	**SS**	stratum spinosum
D	dermis	**P**	papilla	**swG**	sweat glands
d	ducts	**PL**	papillary layer		
E	epidermis	**RL**	reticular layer		

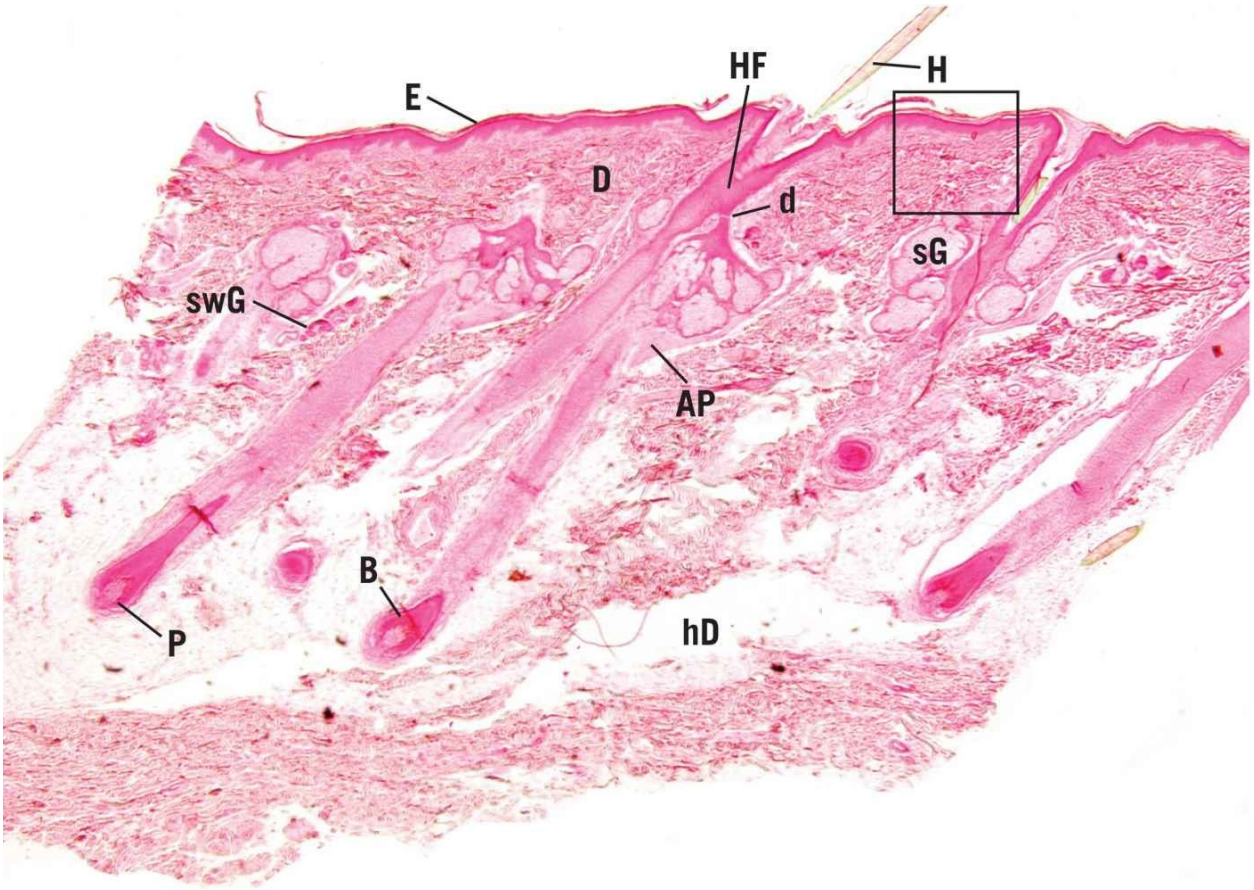

FIGURE 1

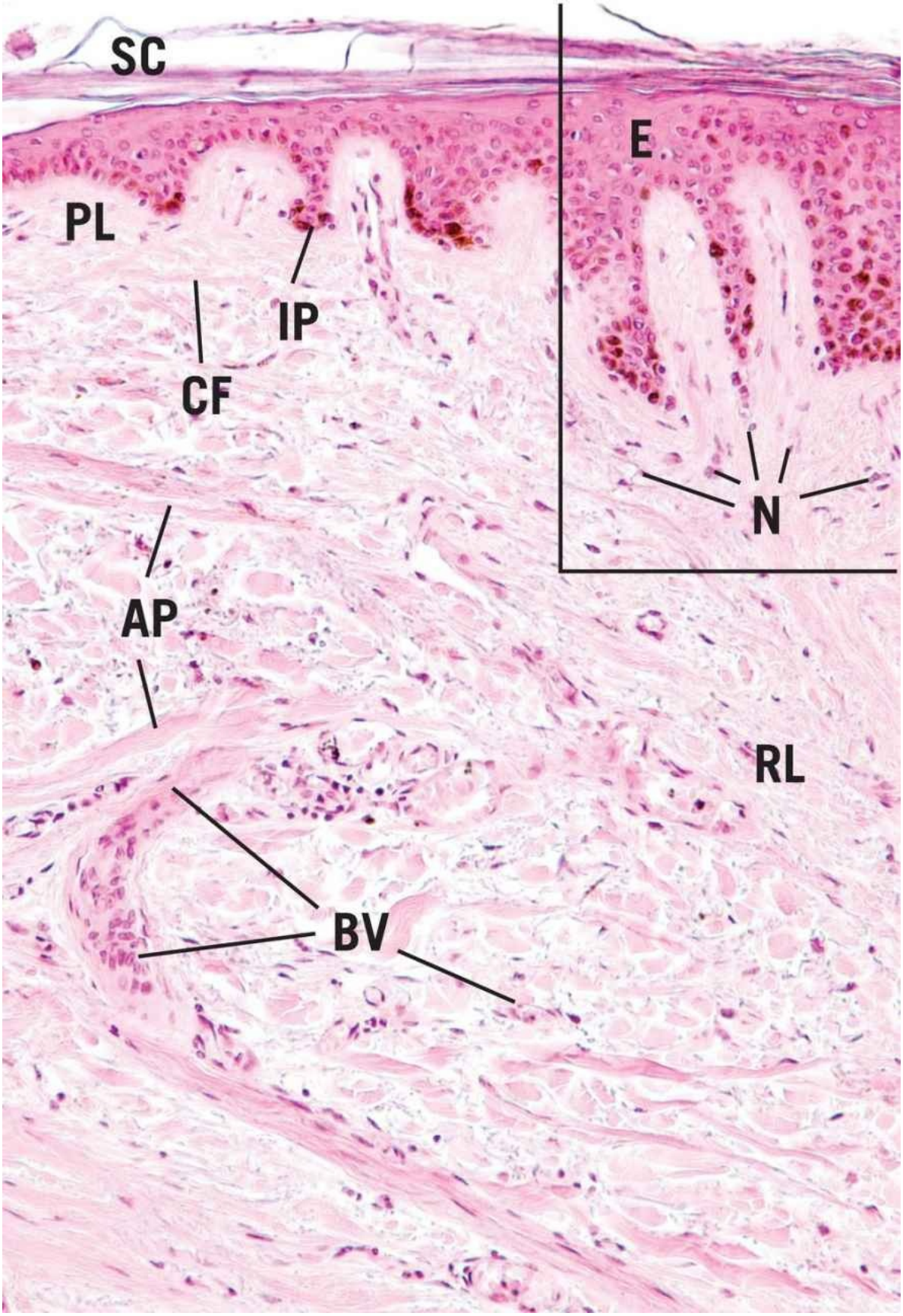
SC
E
PL
IP
CF
N
AP
RL
BV

FIGURE 2

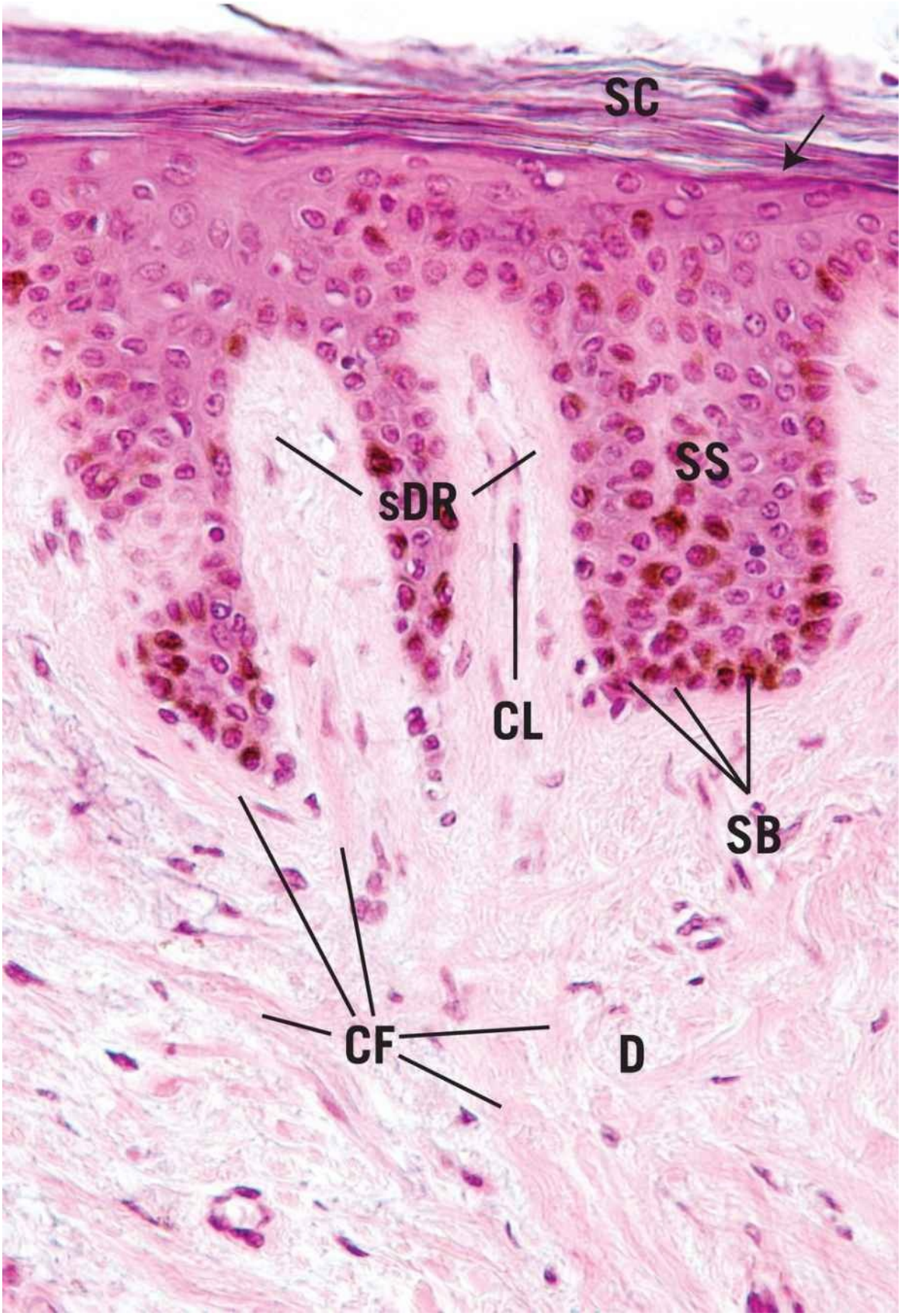
SC
SS
sDR
CL
SB
CF
D

FIGURE 3

PLATE 11-3 Hair Follicles and Associated Structures, Sweat Glands

FIGURE 1 Hair follicle. l.s. Human. Paraffin section. ×132.

The terminal expansion of the hair follicle, known as the bulb, is composed of a connective tissue, papilla (P), enveloped by epithelially derived cells of the **hair root** (HR). The mitotic activity responsible for the growth of hair occurs in the matrix, from which several concentric sheaths of epithelial cells emerge to be surrounded by a **connective tissue sheath** (CTS). Color of hair is due to the intracellular pigment that accounts for the dark appearance of some cells (*arrow*).

FIGURE 2 Hair follicle. x.s. Human. Paraffin section. ×132.

Many of the layers comprising the growing hair follicle may be observed in these cross sections. The entire structure is surrounded by a connective tissue sheath (CTS), which is separated from the epithelially derived components by a specialized basement membrane, the **inner glassy membrane** (BM). The clear polyhedral cells compose the **external root sheath** (ERS), which surrounds the **internal root sheath** (IRS), whose cells become keratinized. At the neck of the hair follicle, where the ducts of the sebaceous glands enter, the internal root sheath disintegrates, providing a lumen into which sebum and apocrine sweat are discharged. The **cuticle** (Cu) and **cortex** (Co) constitute the highly keratinized components of the hair, whereas the medulla is not visible at this magnification. Note the presence of **arrector pili muscle** (AP).

FIGURE 3 Sebaceous gland. Human. Paraffin section. ×132.

Sebaceous glands (sG) are branched, acinar holocrine glands, which produce an oily sebum. The secretion of these glands is delivered into the lumen of a **hair**

follicle (HF), with which sebaceous glands are associated. **Basal cells** (BC), located at the periphery of the gland, undergo mitotic activity to replenish the dead cells, which, in holocrine glands, become the secretory product. Note that as these cells accumulate sebum in their cytoplasm, they degenerate, as evidenced by the gradual pyknosis of their **nuclei** (N). Observe the **arrector pili muscle** (AP), which cradles the sebaceous glands.

FIGURE 4 Sweat gland. Monkey. Plastic section. ×132.

The simple, coiled, tubular eccrine gland is divided into two compartments: a secretory portion (s) and a **duct** (d). The secretory portion of the gland consists of a simple cuboidal epithelium, composed of dark and clear secretory cells (which cannot be distinguished from each other unless special procedures are utilized). Intercellular canaliculi are noted between clear cells, which are smaller than the **lumen** (L) of the gland. **Ducts** (d) may be recognized readily since they are darker staining and composed of stratified cuboidal epithelium. *Insets a and b*. **Duct and secretory unit. Monkey. Plastic section.** ×540. The duct is readily evident, since its **lumen** (L) is surrounded by two layers of cuboidal cells. **Secretory cells** (s) of the eccrine sweat gland are surrounded by darker staining **myoepithelial cells** (My). Hair root, eccrine sweat gland, and sebaceous gland.

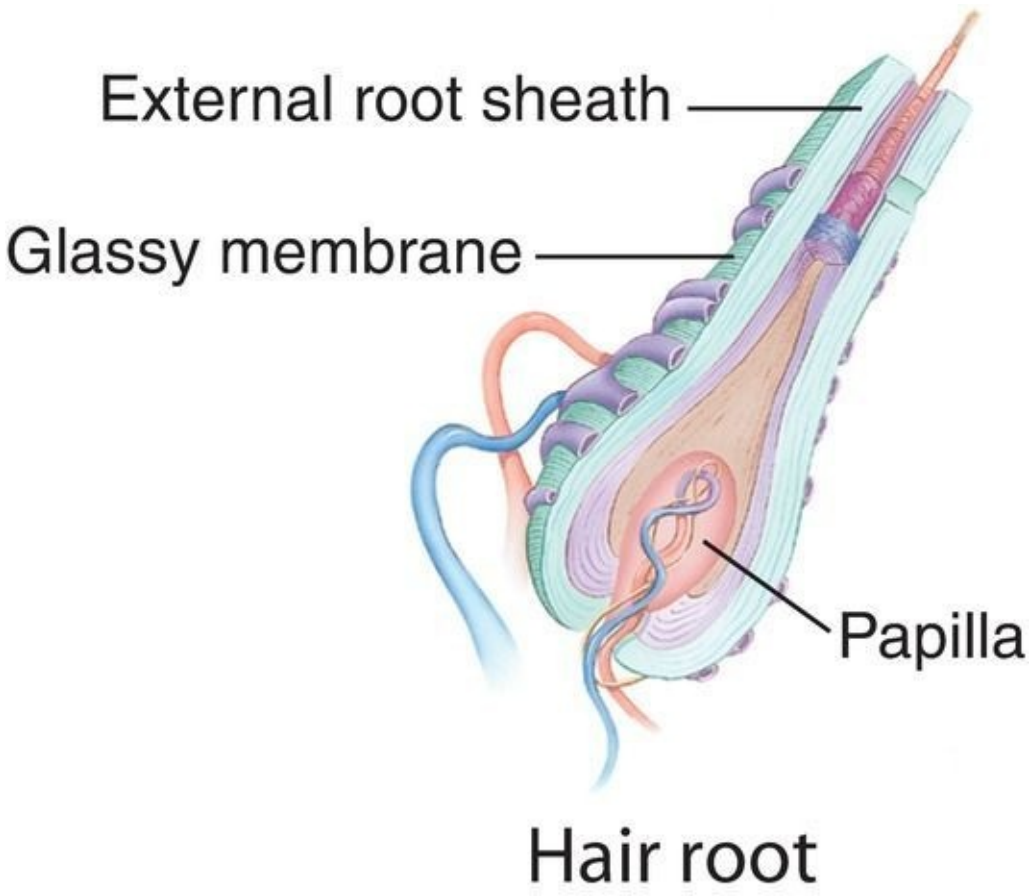
External root sheath
Glassy membrane
Papilla
Hair root

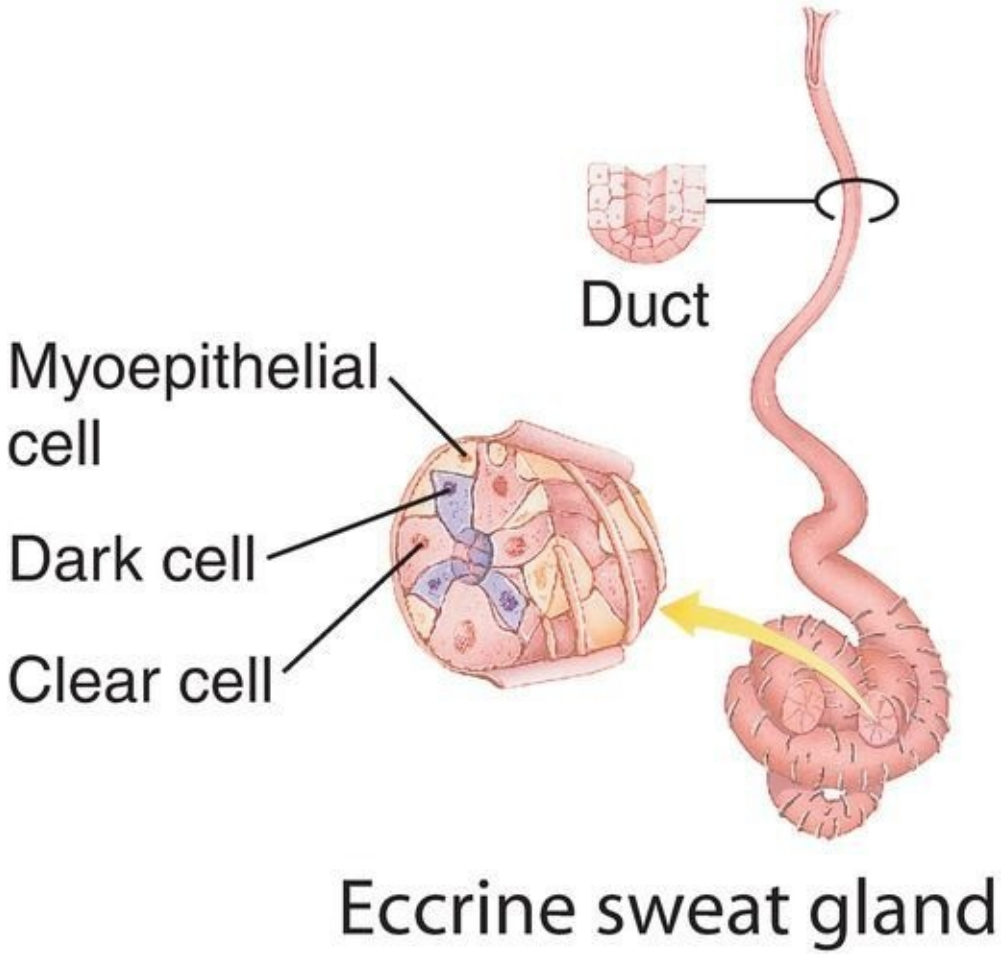
Duct
Myoepithelial cell
Dark cell
Clear cell
Eccrine sweat gland

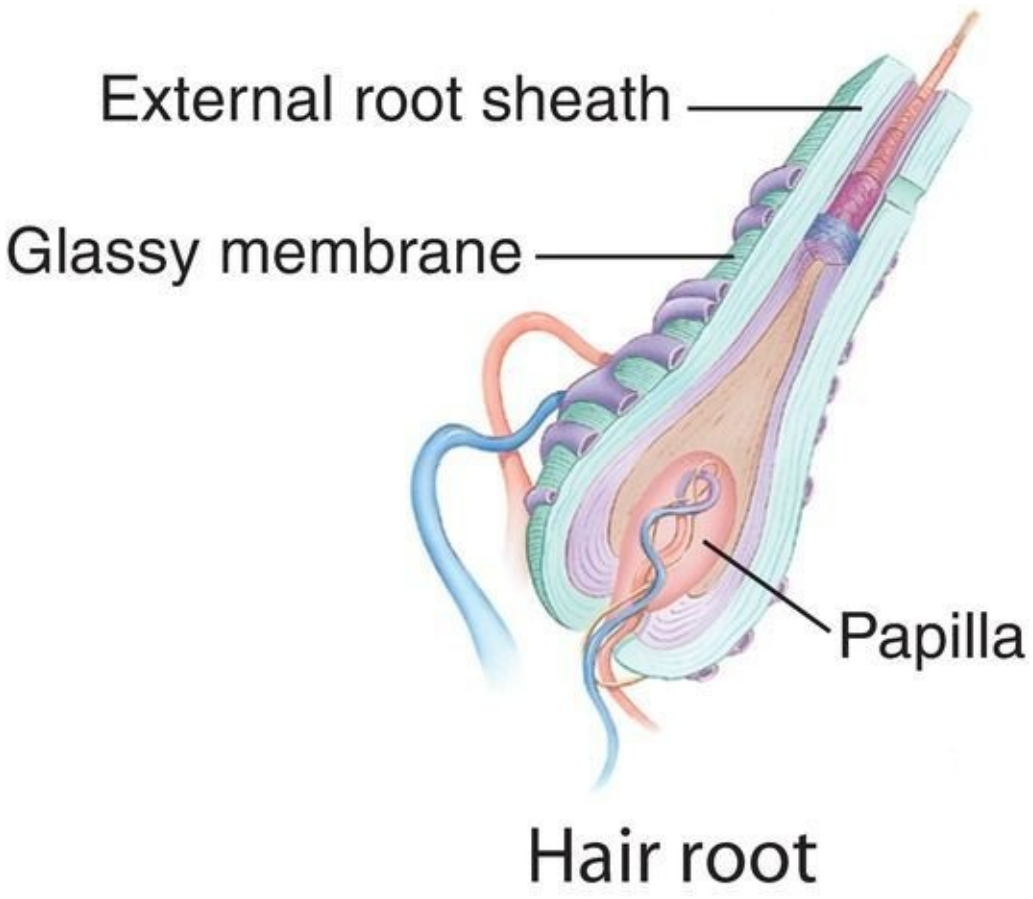

KEY

AP	arrector pili muscle	**Cu**	cuticle	**L**	lumen
BC	basal cells	**d**	ducts	**My**	myoepithelial cells
BM	inner glassy membrane	**ERS**	external root sheath	**N**	nucleus
Co	cortex	**HF**	hair follicle	**P**	papilla
CTS	connective tissue sheath	**HR**	hair root	**s**	secretory
		IRS	internal root sheath	**sG**	sebaceous glands

CTS
HR
P

FIGURE 1

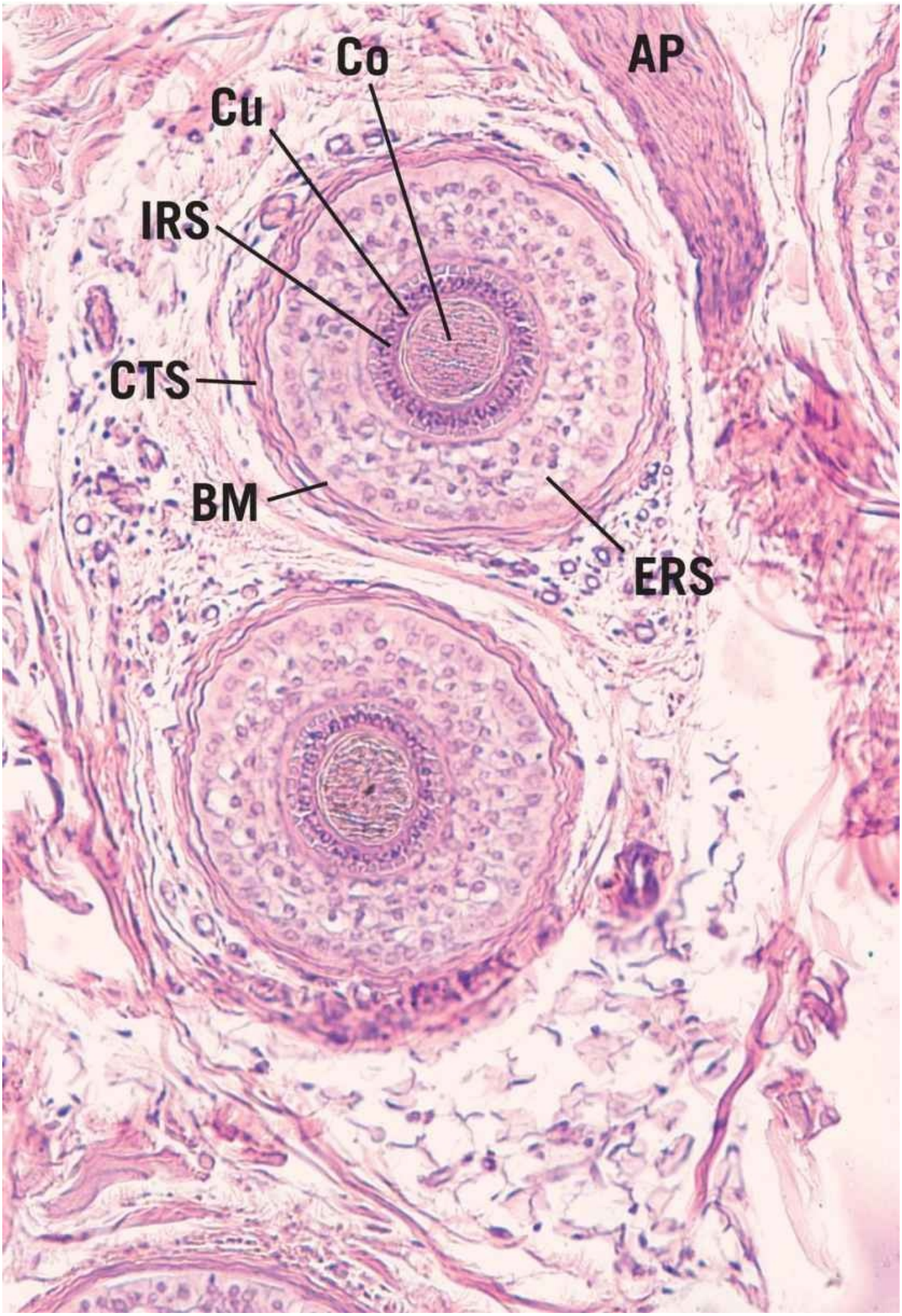
Co
AP
Cu
IRS
CTS
BM
ERS

FIGURE 2

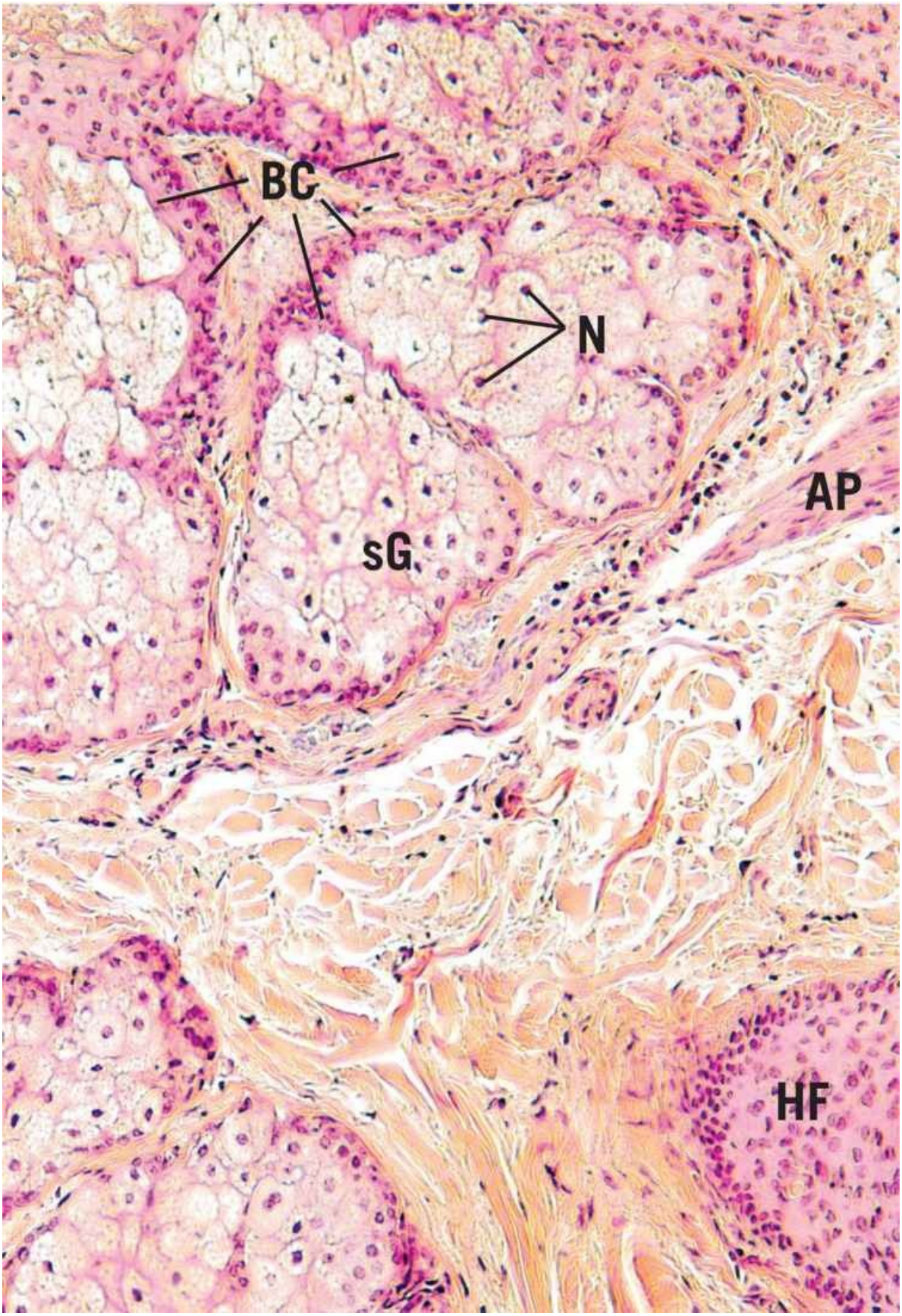
BC
N
AP
sG
HF

FIGURE 3

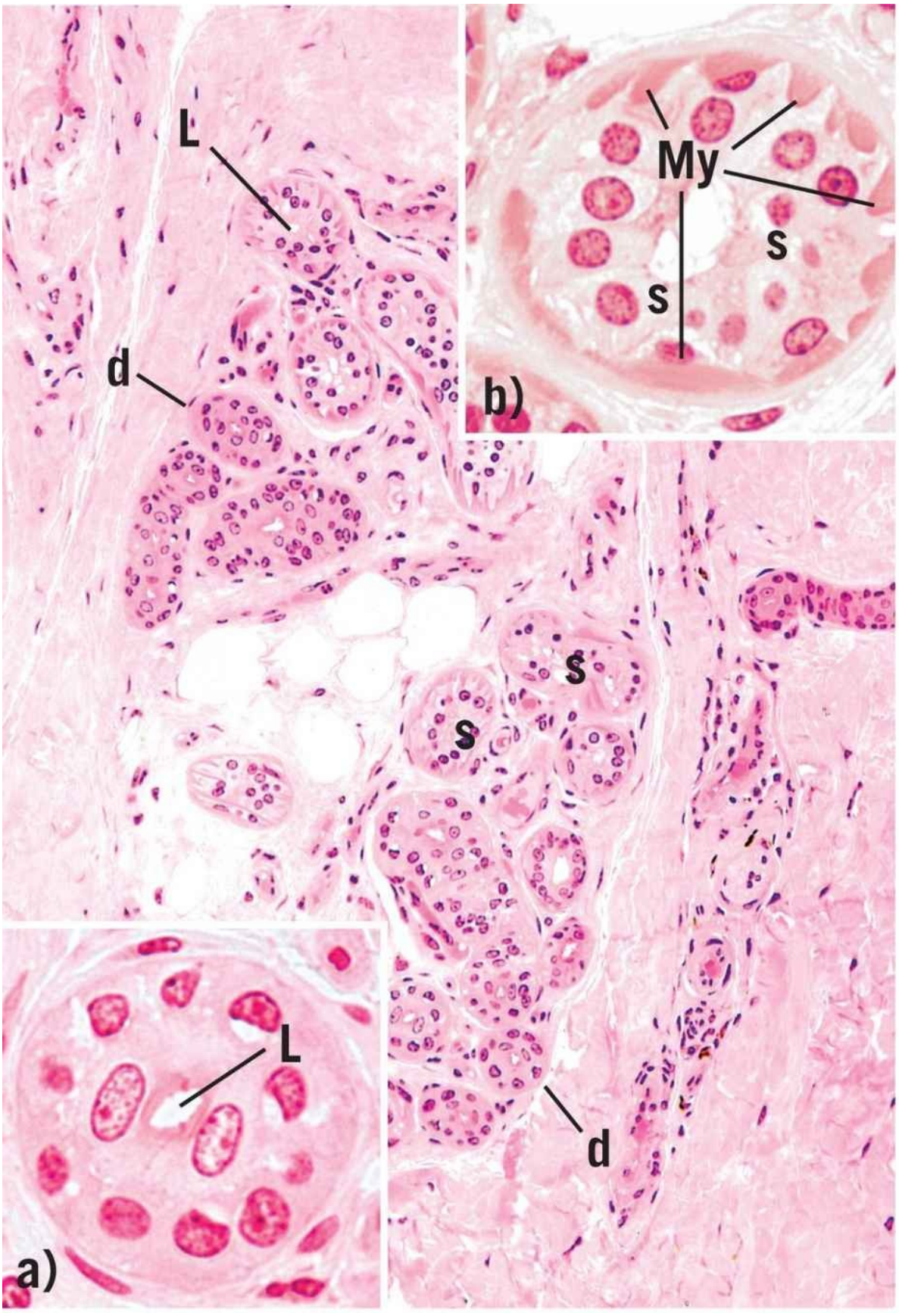
L
d
b)
My
s
s
s
s
d
a)
L

FIGURE 4

PLATE 11-4 Nail, Pacinian and Meissner's Corpuscles

FIGURE 1 Fingernail. l.s. Paraffin section. ×14.

The nail is a highly keratinized structure that is located on the dorsal surface of the **distal phalanx** (Ph) of each finger and toe. The horny **nail plate** (NP) extends deep into the dermis, forming the **nail root** (NR). The epidermis of the distal phalanx forms a continuous fold, resulting in the **eponychium** (Ep), or cuticle, the **nail bed** (NB) underlying the nail plate, and the **hyponychium** (Hy). The epithelium (*arrow*) surrounding the nail root is responsible for the continuous elongation of the nail. The **dermis** (D) between the nail bed and the **bone** (Bo) of the distal phalanx is tightly secured to the **fibrous periosteum** (FP). Note that this is a developing finger, as evidenced by the presence of **hyaline cartilage** (HC) and endochondral osteogenesis (*arrowheads*).

FIGURE 2 Fingernail. x.s. Paraffin section. ×14.

The **nail plate** (NP) in cross section presents a convex appearance. On either side, it is bordered by a **nail wall** (NW), and the groove it occupies is referred to as the lateral **nail groove** (NG). The **nail bed** (NB) is analogous to four layers of the epidermis, whereas the nail plate represents the stratum corneum. The **dermis** (D), deep to the nail bed, is firmly attached to the **fibrous periosteum** (FP) of the **bone** (Bo) of the terminal phalanx. Observe that the fingertip is covered by thick skin whose **stratum corneum** (SC) is extremely well developed. The small, darkly staining structures in the dermis are **sweat glands** (swG).

FIGURE 3 Meissner's corpuscle. Paraffin section. ×540.

Meissner's corpuscles are oval, encapsulated mechanoreceptors lying in dermal ridges just deep to the stratum basale (SB). They are especially prominent in the

genital areas, lips, fingertips, and soles of the feet. A connective tissue **capsule** (Ca) envelops the corpuscle. The **nuclei** (N) within the corpuscle belong to flattened (probably modified) Schwann cells, which are arranged horizontally in this structure. The afferent **nerve fiber** (NF) pierces the base of Meissner's corpuscle, branches, and follows a tortuous course within the corpuscle.

FIGURE 4 Pacinian corpuscle. Paraffin section. ×132.

Pacinian corpuscles, located in the dermis and hypodermis, are mechanoreceptors. They are composed of a **core** with an **inner** (IC) and an **outer** (OC) region, as well as a **capsule** (Ca) that surrounds the core. The inner core invests the afferent **nerve fiber** (NF), which loses its myelin sheath soon after entering the corpuscle. The core cells are modified Schwann cells, whereas the components of the capsule are continuous with the endoneurium of the afferent nerve fiber. Pacinian corpuscles are readily recognizable in section since they resemble the cut surface of an onion. Observe the presence of an **arrector pili muscle** (AP) and profiles of **ducts** (d) of a sweat gland in the vicinity of, but not associated with, the pacinian corpuscle.

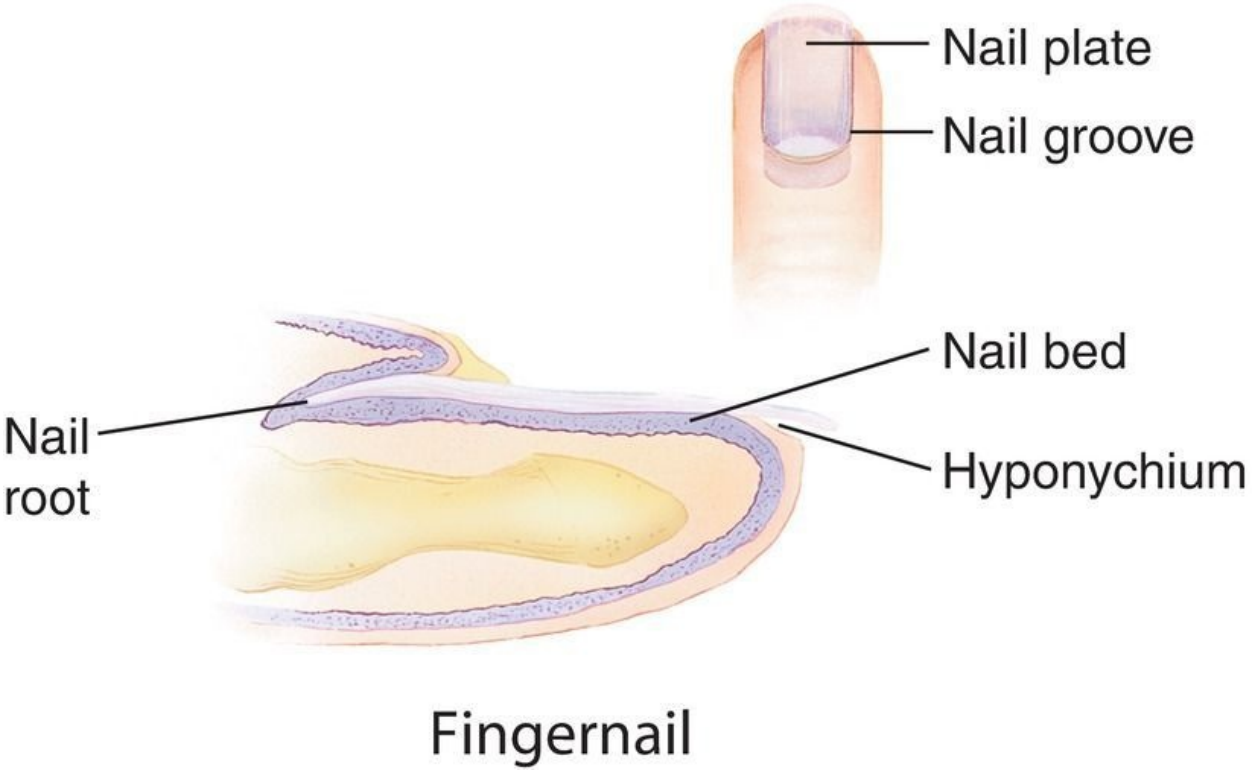

KEY

AP	arrector pili	**Hy**	hyponychium	**NW**	nail wall
Ca	capsule	**IC**	inner core	**OC**	outer core
Bo	bone	**N**	nuclei	**Ph**	distal phalanx
D	dermis	**NB**	nail bed	**SC**	stratum corneum
d	duct	**NF**	nerve fiber	**SB**	stratum basale
Ep	eponychium	**NG**	nail groove	**swG**	sweat glands
FP	fibrous periosteum	**NP**	nail plate		
HC	hyaline cartilage	**NR**	nail root		

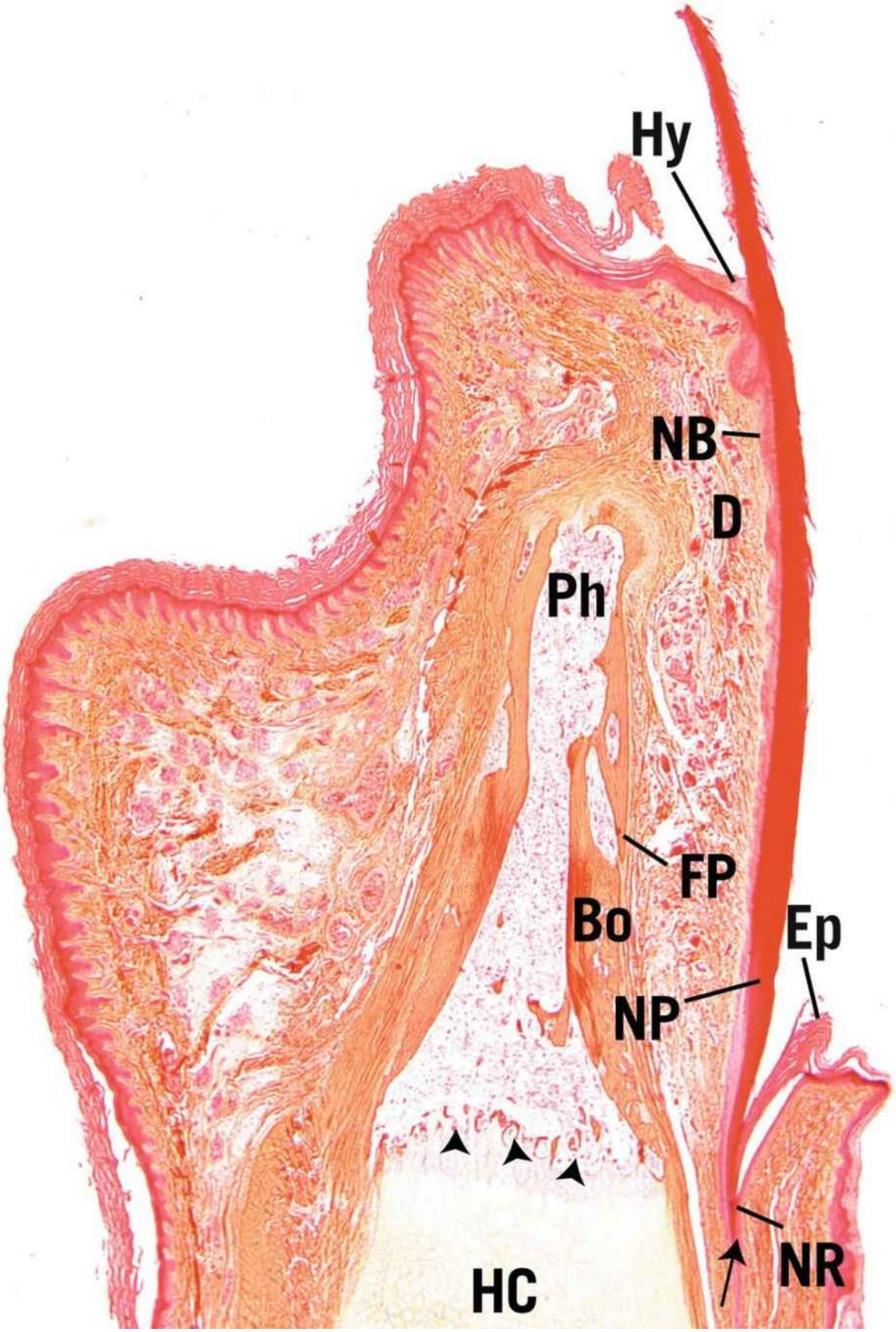
Hy
NB
D
Ph
FP
Bo
Ep
NP
NR
HC

FIGURE 1

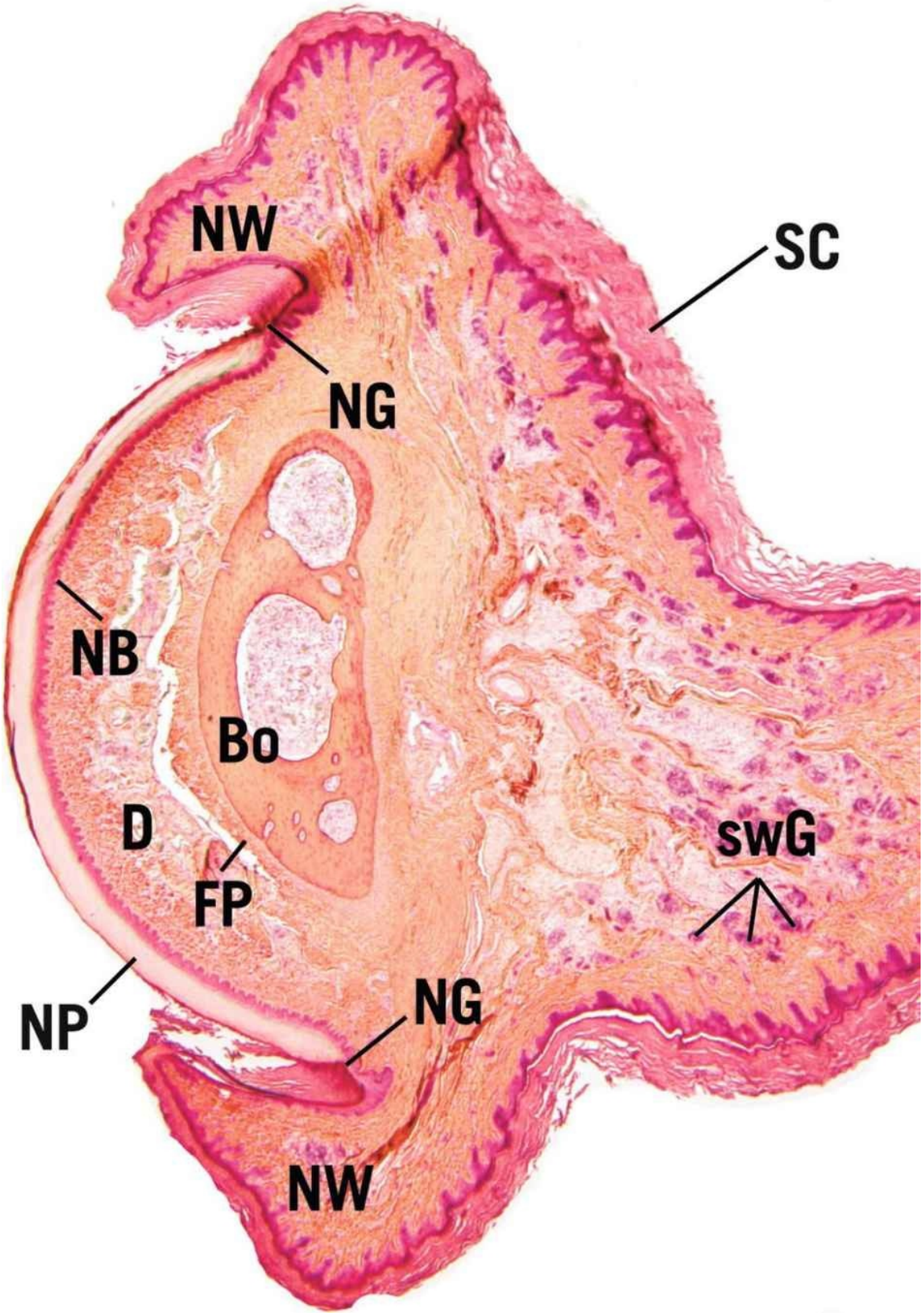
NW
SC
NG
NB
Bo
D
FP
swG
NP
NG
NW

FIGURE 2

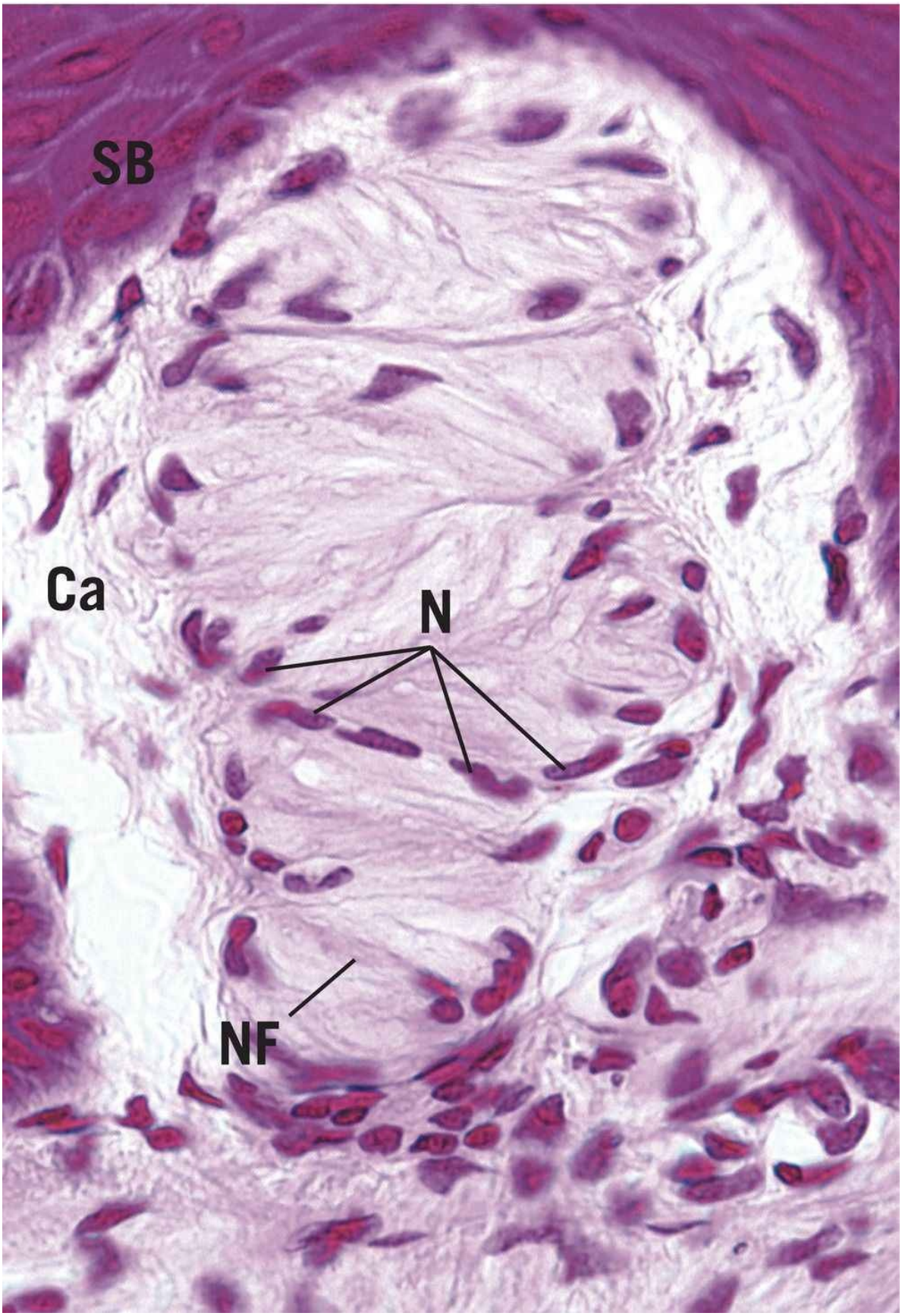
SB
Ca
N
NF

FIGURE 3

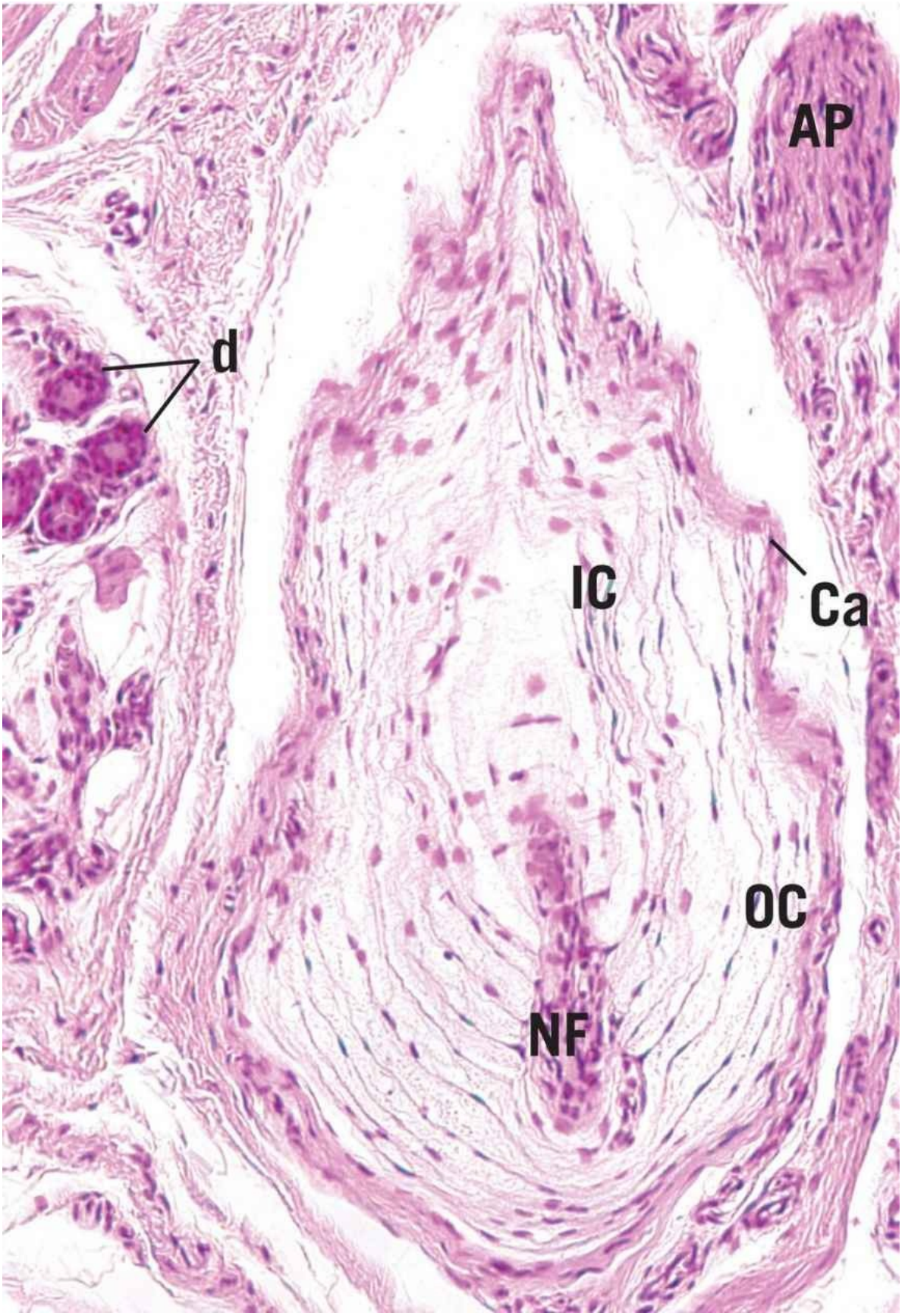
AP
d
IC
Ca
OC
NF

FIGURE 4

PLATE 11-5 Sweat Gland, Electron Microscopy

FIGURE 1 Sweat gland. x.s. Human. Electron microscopy. ×5,040.

Tight junctions (*arrows*) occur at three locations in the secretory coil of human sweat glands: (1) between **clear cells** (C) separating the lumen of the intercellular canaliculus (*arrowhead*) and the basolateral intercellular space; (2) between two **dark cells** (D) separating the main lumen and the lateral intercellular space; and (3) between a clear cell and a dark cell, separating the main lumen (L) and intercellular space. Note the presence of **secretory granules** (SG) and **myoepithelial cell** (ME). (From Briggman JV, Bank HL, Bigelow JB, et al. Structure of the tight junctions of the human eccrine sweat gland. Am J Anat 1981;162:357–368.)

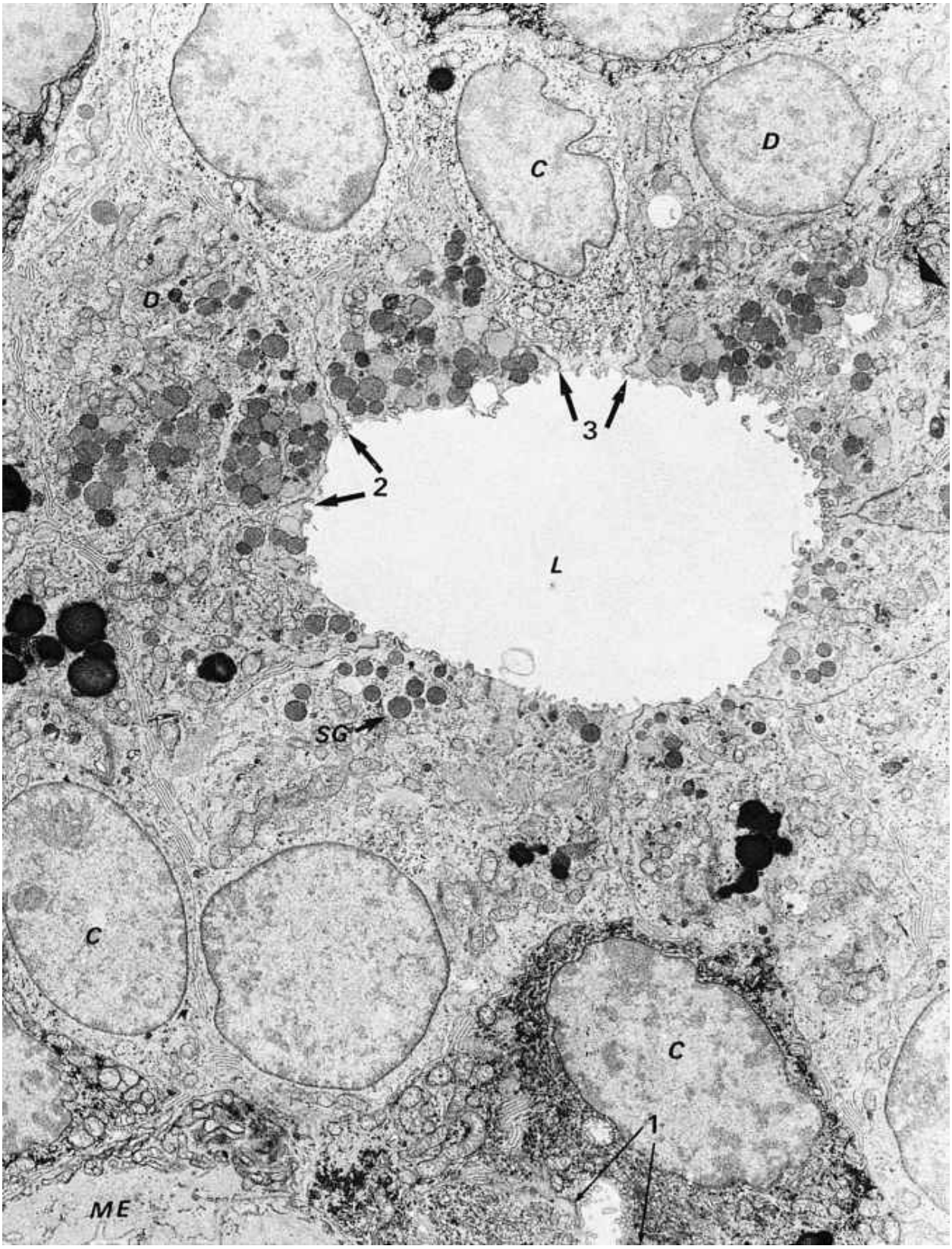

FIGURE 1

Selected Review of Histologic Images

REVIEW PLATE 11-1

FIGURE 1 Thick skin. Human. Paraffin section. ×56.

This low-magnification photomicrograph of the skin of the human palm displays **epidermal ridges** (ER), the **dermis** (D), and the **hypodermis** (HD). The **stratum corneum** (SC) is clearly visible even at this magnification as are the **ducts** (d) of the sweat glands as they penetrate the epidermis. The dermis is quite **vascular** (BV), but the epidermis is always avascular. **Sweat glands** (Sg) are always located in both the dermis and the hypodermis.

FIGURE 2 Thick skin. Human. Paraffin section. ×270.

This higher magnification of the interface between the epidermis and the dermis presents the **stratum spinosum** (SS) and stratum basale also known as **stratum germinativum** (SG) of the epidermis. Observe the rich vascular supply, mostly **capillaries** (Ca) of the papillary region of the dermis and the numerous **melanocytes** (M) located in the stratum basale.

FIGURE 3 Human glabrous skin (thin skin). Paraffin section. ×132.

Most of the body is covered by glabrous skin (hairy skin), composed of a stratified squamous keratinized epithelium and an underlying connective tissue component, known as the dermis. Note that the **keratin layer** (K) of the **epithelium** (E) of glabrous skin is relatively thin, when compared to the thick skin of the palm of the hand and the sole of the foot. The rete apparatus,

composed of **epithelial ridges** (R) and **dermal ridges** (P), is well developed but not as extensive as that of thick skin. The *boxed area* appears at a higher magnification in Figure 2.

FIGURE 4 Human glabrous skin (thin skin). Paraffin section. ×270.

This higher magnification of the boxed area of glabrous skin of the previous photomicrograph displays the **keratin** (K) sloughing off the free surface of the stratified squamous keratinized epithelium. Note that a **basement membrane** (BM) separates the epidermis from the dermis. Also observe the rete apparatus as evident from the presence of **epithelial ridges** (R) that interdigitate with **dermal ridges** (P) of the dermis.

KEY

BM	basement membrane	**E**	epithelium	**P**	dermal ridge
BV	vascular system (blood vessel)	**ER**	epidermal ridge	**R**	epithelial ridge
d	duct	**HD**	hypodermis	**Sg**	sweat gland
Ca	capillary	**K**	keratin layer	**SG**	stratum germinativum
D	dermis	**M**	melanocyte	**SS**	stratum spinosum

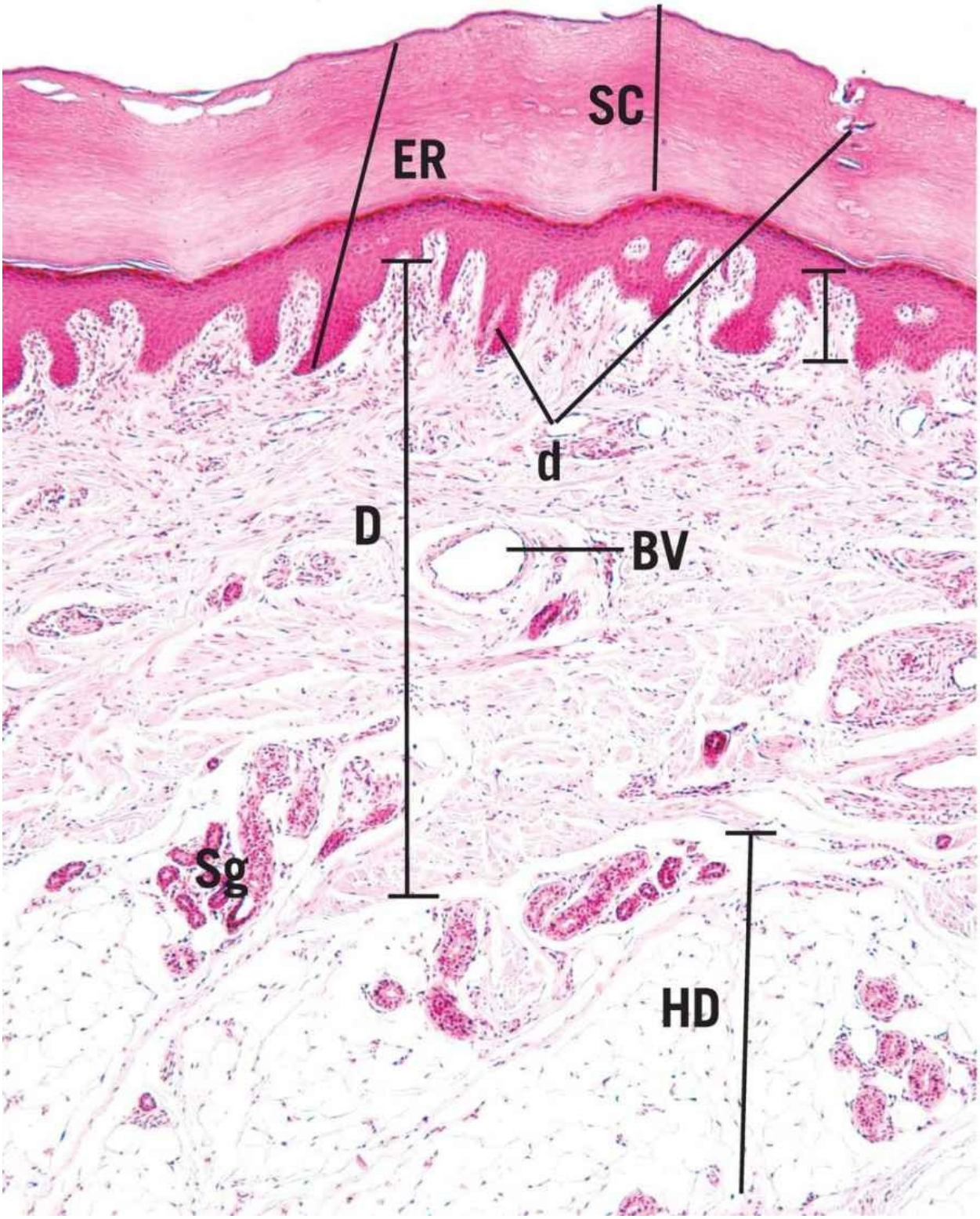

FIGURE 1

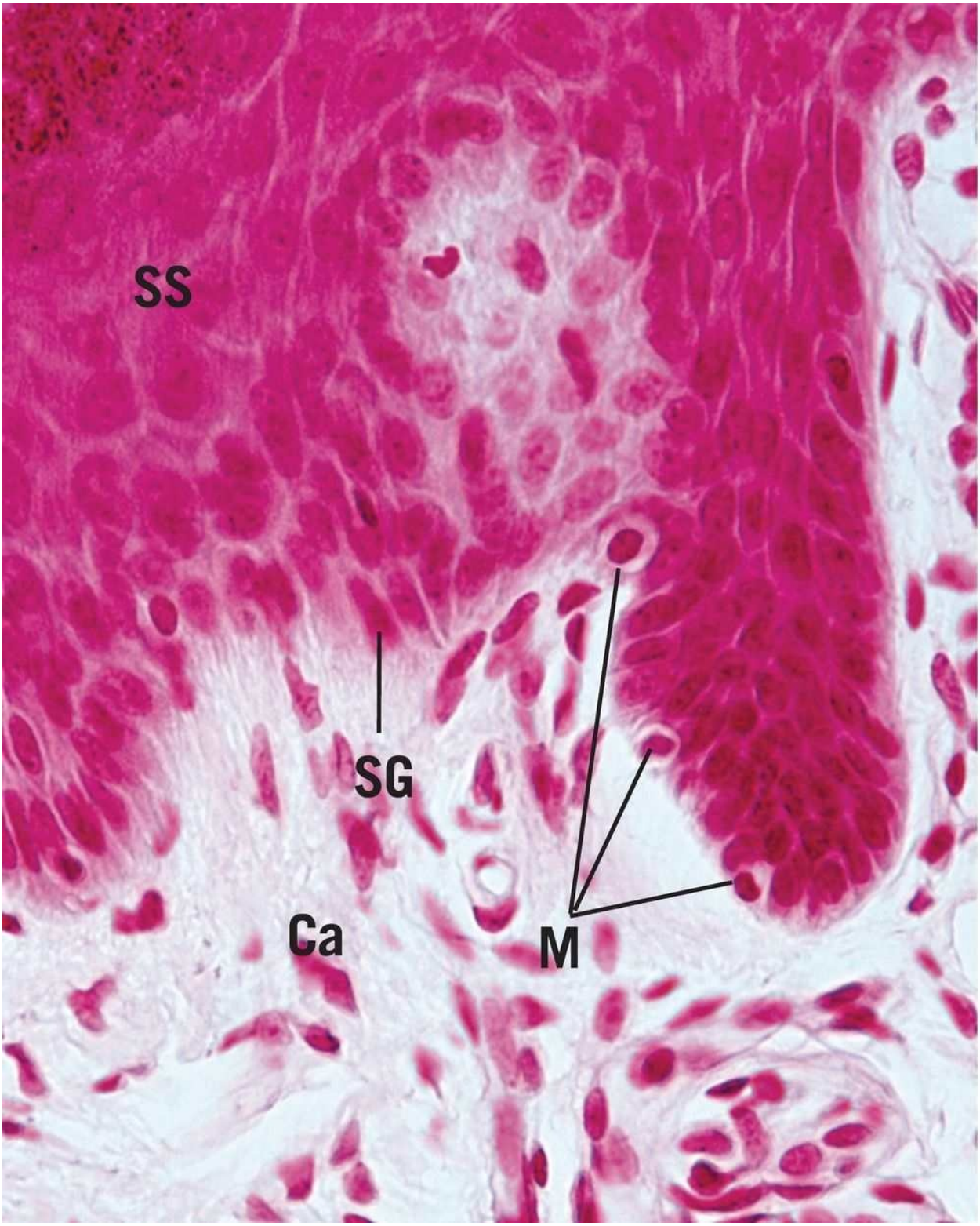

FIGURE 2

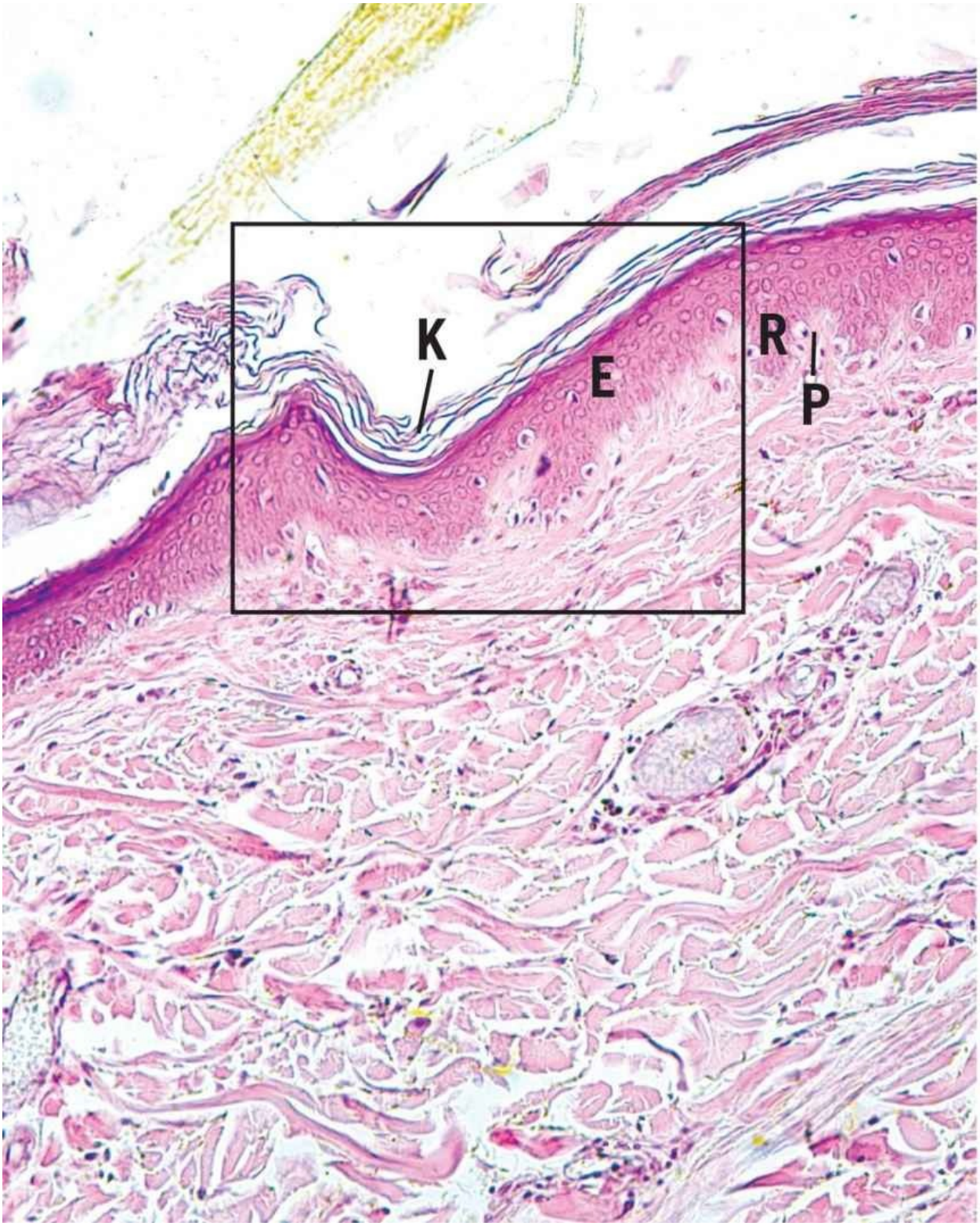

FIGURE 3

FIGURE 4

REVIEW PLATE 11-2

FIGURE 1 Eccrine sweat gland. Human glabrous skin (thin skin). Paraffin section. ×540.

Eccrine sweat glands are simple, unbranched, coiled tubular glands, producing a watery solution. The **secretory portion** (SP) of the gland is composed of a simple cuboidal type of epithelium with two cell types, a lightly staining cell that makes up most of the secretory portion and a darker staining cell that usually cannot be distinguished with the light microscope. Surrounding the secretory portion are myoepithelial cells, which, with their numerous branching processes, encircle the secretory tubule and assist in expressing the fluid into the ducts. The **ducts** (D) are composed of a stratified cuboidal type of epithelium, whose cells are smaller than those of the secretory unit. In histologic sections, therefore, the ducts are always darker than the secretory units.

FIGURE 2 Sebaceous gland. Human glabrous skin (thin skin). Paraffin section. ×540.

This photomicrograph is a high magnification of a sebaceous gland displaying the regenerative **basal cells** (BC) that are responsible for the maintenance of the gland by providing new cells that replace the sebum-forming cells of the gland lie pressed against the **capsule** (Ca) of the gland. **Sebum** (Se) collects in vesicles that fuse as the cell degenerates and the entire dead cell is expressed as the secretory product of this holocrine gland. Observe that as the cell degenerates, its nucleus becomes more and more **pyknotic** (*arrows*).

KEY

BC	basal cell	**D**	duct	**SP**	secretory portion
Ca	capsule	**Se**	sebum		

FIGURE 1

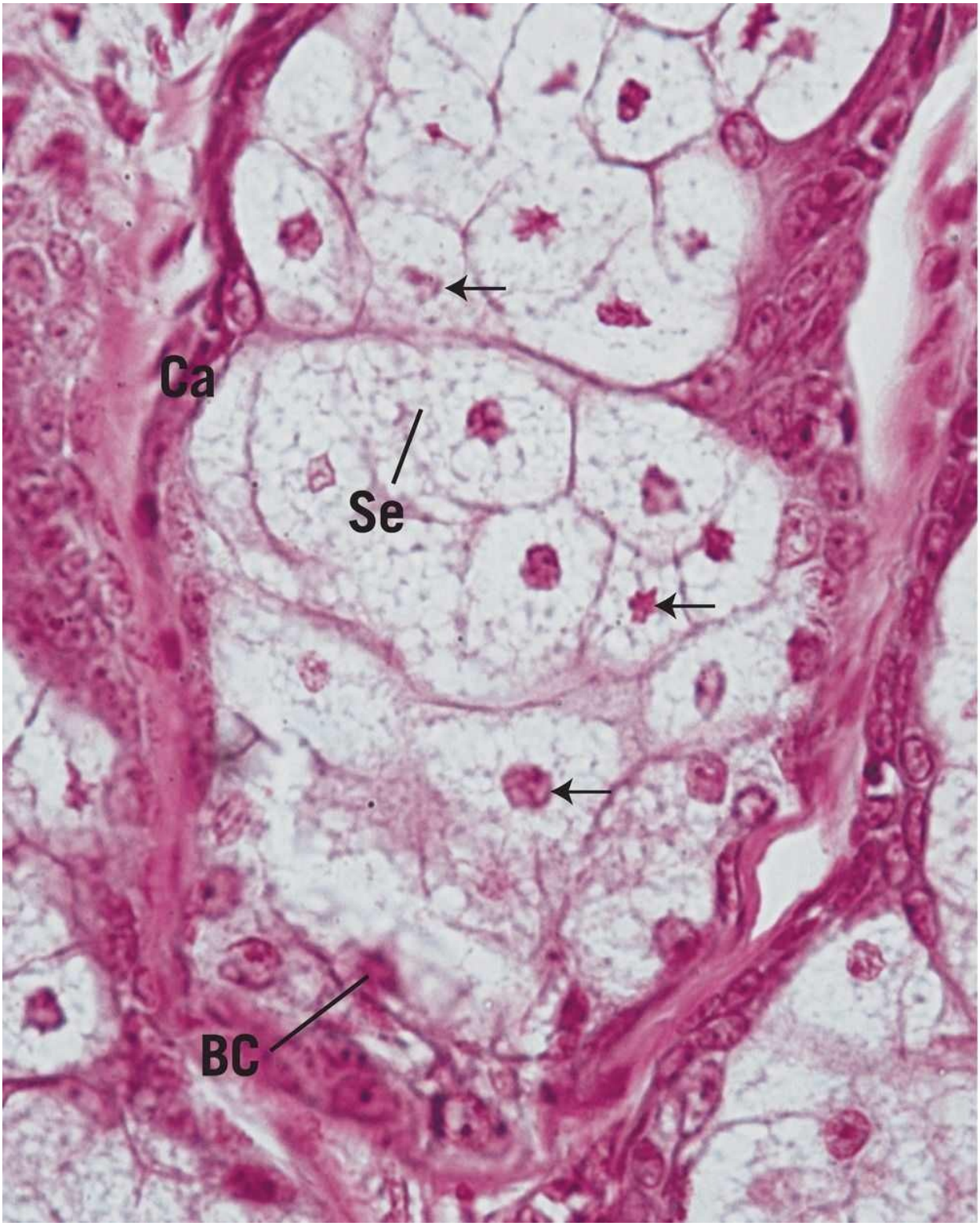

FIGURE 2

Summary of Histological Organization

I. SKIN

A. Epidermis

The **epidermis** constitutes the superficial, epithelially derived region of the skin. It is composed of four cell types: **keratinocytes**, **melanocytes**, **Langerhans cells**, and **Merkel cells**. The keratinocytes are arranged in five layers, and the remaining three cell types are interspersed among them. The five layers of the epidermis are

1. Stratum Basale

A single layer of cuboidal to columnar cells that stand on the **basement membrane**. This is a region of cell division. It also contains **melanocytes** and **Merkel cells**.

2. Stratum Spinosum

Composed of many layers of polyhedral **prickle cells** bearing **intercellular bridges**. Mitotic activity is also present. It also contains **Langerhans cells** and processes of **melanocytes**.

3. Stratum Granulosum

Cells that are somewhat flattened and contain **keratohyalin granules**. It is absent as a distinct layer in thin skin.

4. Stratum Lucidum

A thin, translucent layer whose cells contain **eleidin**. It is also absent in thin skin.

5. Stratum Corneum

Composed of **squames** packed with **keratin**. Superficial squames are desquamated.

B. Dermis

The **dermis** is a **dense, irregular, collagenous connective tissue** subdivided into two layers: papillary and reticular.

1. Papillary Layer

The **dermal ridges** (dermal papillae) and **secondary dermal ridges** interdigitate with the **epidermal ridges** (and **interpapillary pegs**) of the epidermis. **Collagen fibers** are slender in comparison with those of deeper layers of the dermis. Dermal ridges house **capillary loops** and **Meissner's corpuscles**.

2. Reticular Layer

The **reticular layer** of skin is composed of coarse bundles of collagen fibers. It supports a **vascular plexus** and interdigitates with the underlying **hypodermis**. Frequently, it houses **hair follicles**, **sebaceous glands**, and **sweat glands**. **Krause's end bulbs** and **pacinian corpuscles** may also be present.

II. APPENDAGES

A. Hair

Hair is an **epidermal** downgrowth embedded into dermis or hypodermis. It has a free **shaft** surrounded by several layers of cylindrical sheaths of cells. The terminal end of the hair follicle is expanded as the **hair bulb**, composed of connective tissue **papilla** and the **hair root**. The concentric layers of the follicle are:

1. Connective Tissue Sheath

2. Glassy Membrane

A modified basement membrane.

3. External Root Sheath

Composed of a few layers of polyhedral cells and a single layer of columnar cells.

4. Internal Root Sheath

Composed of three layers: **Henle's layer**, **Huxley's layer**, and the **cuticle**. The internal root sheath stops at the neck of the follicle, where sebaceous gland ducts open into the hair follicle, forming a **lumen** into which the sebum is delivered.

5. Cuticle of the Hair

Composed of highly keratinized cells that overlap each other.

6. Cortex

The bulk of the hair, composed of highly keratinized cells.

7. Medulla

A thin core of the hair whose cells contain soft keratin.

B. Sebaceous Glands

Sebaceous glands are in the forms of **saccules** associated with hair follicles. They are **branched alveolar holocrine glands** that produce an oily **sebum**. Secretions are delivered into the neck of the hair follicle via short, wide **ducts**. **Basal cells** are regenerative cells of sebaceous glands, located at the periphery of the **saccule**.

C. Arrector Pili Muscle

Arrector pili muscles are bundles of smooth muscle cells extending from the **hair follicle** to the **papillary layer** of the dermis. They cradle the **sebaceous gland**. Contractions of these muscle fibers elevate the hair, forming “goose bumps,” release heat, and assist in the delivery of sebum from the gland into its duct.

D. Sweat Glands

1. Sweat Glands

Simple, **coiled**, **tubular** glands whose **secretory portion** is composed of a simple cuboidal epithelium. **Dark cells** and **light cells** are present with **intercellular canaliculi** between cells. **Myoepithelial cells** surround the secretory portion.

2. Ducts

Composed of a stratified cuboidal (two-cell-thick) epithelium. Cells of the duct are darker and smaller than those of the secretory portions. Ducts pierce the base of the epidermal ridges to deliver sweat to the outside.

E. Nail

The horny **nail plate** sits on the **nail bed**. It is bordered laterally by the **nail wall**, the base of which forms the **lateral nail groove**. The **eponychium** (cuticle) is above the nail plate. The **hyponychium** is located below the free end of the nail plate. The posterior aspect of the nail plate is the **nail root**, which lies above the **matrix**, the area responsible for the growth of the nail.

CHAPTER 12

RESPIRATORY SYSTEM

CHAPTER OUTLINE

GRAPHICS

Graphic 12-1	Conducting Portion of Respiratory System p. 330
Graphic 12-2	Respiratory Portion of Respiratory System p. 331

TABLES

Table 12-1	Summary Table of Respiratory System p. 324
Table 12-2	Components of the Blood–Air Barrier p. 325

PLATES

Plate 12-1	Olfactory Mucosa, Larynx p. 332
Figure 1	Olfactory area. Human
Figure 2	Olfactory epithelium. Human
Figure 3	Intraepithelial gland. Human
Figure 4	Larynx. Human l.s.
Plate 12-2	Trachea p. 334
Figure 1	Trachea l.s.
Figure 2	Trachea l.s.
Figure 3	Trachea l.s.
Plate 12-3	Respiratory Epithelium and Cilia, Electron Microscopy (EM) p. 336
Figure 1	Tracheal epithelium (EM)
Plate 12-4	Bronchi, Bronchioles p. 338
Figure 1	Lung
Figure 2	Intrapulmonary bronchus x.s.
Figure 3	Bronchiole x.s.
Figure 4	Terminal bronchioles x.s.
Plate 12-5	Lung Tissue p. 340
Figure 1	Respiratory bronchiole
Figure 2	Alveolar duct. Human l.s.
Figure 3	Interalveolar septum
Figure 4	Lung. Dust cells
Plate 12-6	Blood–Air Barrier, Electron Microscopy (EM) p. 342
Figure 1	Blood–air barrier (EM)
Review Plate 12-1 p. 344	
Figure 1	Trachea. Monkey l.s. Paraffin section
Figure 2	Trachea. Monkey l.s. Paraffin section
Figure 3	Trachea. Monkey l.s. Paraffin section
Figure 4	Intrapulmonary bronchus. Monkey x.s. Paraffin section
Review Plate 12-2 p. 346	
Figure 1	Bronchiole. Opossum x.s. Paraffin section.
Figure 2	Respiratory bronchiole. Monkey l.s. Paraffin section

The respiratory system functions in exchanging carbon dioxide for oxygen, which will then be distributed to all of the tissues of the body. The process of **respiration** is a four-part endeavor, only two of which, **breathing** (**ventilation**) and the exchange of oxygen for carbon dioxide, known as **external respiration**, occur within the respiratory system. The third and fourth components, the **transport of gases** by the bloodstream and the exchange of carbon dioxide for

oxygen that occurs at the cellular level, known as **internal respiration**, occur outside the respiratory system. To accomplish the exchange of oxygen for carbon dioxide, that is, external respiration, air must be brought to that portion of the respiratory system where exchange of gases can occur.

The respiratory system, therefore, has a **conducting portion** and a **respiratory portion**. Some of the larger conduits of the conducting portion are extrapulmonary whereas its smaller components are intrapulmonary. The respiratory portions, however, are completely intrapulmonary. The luminal diameters of the various conduits can be modified by the presence of smooth muscle cells along their length.

Conducting Portion of the Respiratory System

The extrapulmonary region of the conducting portion consists of the nasal cavities, pharynx, larynx, trachea, and bronchi. The intrapulmonary region entails the intrapulmonary bronchi, bronchioles, and terminal bronchioles (see Graphic 12-1 and Table 12-1).

Table 12-1 Summary Table of Respiratory System

Division	Region	Skeleton	Glands	Epithelium	Cilia	Goblet Cells	Special Features
Nasal cavity	Vestibule	Hyaline cartilage	Sebaceous and sweat glands	Stratified squamous keratinized	No	No	Vibrissae
	Respiratory	Bone and hyaline cartilage	Seromucous	Pseudostratified ciliated columnar	Yes	Yes	Large venous plexus
	Olfactory	Nasal conchae (bone)	Bowman's glands	Pseudostratified ciliated columnar	Yes	No	Basal cells, sustentacular cells, olfactory cells, nerve fibers
Pharynx	Nasal	Muscle	Seromucous glands	Pseudostratified ciliated columnar	Yes	Yes	Pharyngeal tonsil, eustachian tube
	Oral	Muscle	Seromucous glands	Stratified squamous nonkeratinized	No	No	Palatine tonsils
Larynx		Hyaline and elastic cartilage	Mucous and seromucous glands	Stratified squamous nonkeratinized and pseudostratified ciliated columnar	Yes	Yes	Vocal cords, epiglottis, some taste buds
Trachea and extrapulmonary (primary bronchi)		C-rings of hyaline cartilage	Mucous and seromucous glands	Pseudostratified ciliated columnar	Yes	Yes	Trachealis muscle, elastic lamina
Intrapulmonary conducting	Secondary bronchi	Plates of hyaline cartilage	Seromucous glands	Pseudostratified ciliated columnar	Yes	Yes	Two helical-oriented ribbons of smooth muscle
	Bronchioles	Smooth muscle	None	Simple columnar to simple cuboidal	Yes	Only in larger bronchioles	Club cells
	Terminal bronchiole	Smooth muscle	None	Simple cuboidal	Some	None	<0.5 mm in diameter, club cells
Respiratory	Respiratory bronchiole	Some smooth muscle	None	Simple cuboidal and simple squamous	Some	None	Outpocketings of alveoli
	Alveolar duct	None	None	Simple squamous	None	None	Outpocketings of alveoli, type I pneumocytes, type II pneumocytes, dust cells
	Alveolus	None	None	Simple squamous	None	None	Type I pneumocytes, type II pneumocytes, dust cells

Extrapulmonary Region

The mucosa of the extrapulmonary region of the conducting portion modifies the inspired air by humidifying, cleansing, and adjusting its temperature. This **mucosa** is composed of:

- **pseudostratified ciliated columnar epithelium** (respiratory epithelium) with numerous **goblet cells** and an
- underlying connective tissue sheath that is well endowed with **seromucous glands.**

Modulation of the temperature of the inspired air is accomplished mostly in the **nasal cavity** by the rich vascularity of the connective tissue just deep to its respiratory epithelium. In certain areas, the mucosa of the nasal cavity is modified to function in olfaction and is referred to as the **olfactory mucosa**. The glands in the lamina propria of this region, known as **Bowman's glands**, produce a thin serous secretion that dissolves odoriferous substances, and the **olfactory cells** of the pseudostratified columnar olfactory epithelium perceive these sensory stimuli. In addition to the olfactory cells, two other cell types compose the olfactory epithelium, namely, supporting cells and basal cells. **Supporting cells** do not possess any sensory function, but they manufacture a yellowish-brown pigment that is responsible for the coloration of the olfactory

mucosa; additionally, they insulate and support the olfactory cells. **Basal cells** are small, dark cells that lie on the basement membrane and, probably, are regenerative in function. Axons of the olfactory cells are collected into small nerve bundles that pass through the cribriform plate of the ethmoid bone as the first cranial nerve, the olfactory nerve. Thus, it should be noted that the cell bodies of the olfactory nerve (cranial nerve I) are located in a rather vulnerable place, in the surface epithelium lining the nasal cavity.

The conducting portion of the respiratory system is supported by a skeleton composed of bone and/or cartilage that assists in the maintenance of a patent lumen, whose diameters are controlled by smooth muscle cells located in their walls. The **larynx**, a region of the conducting portion, is designed for phonation and to prevent food, liquids, and foreign objects from gaining access to its lumen. It is composed of three paired and three unpaired cartilages, numerous extrinsic and intrinsic muscles, and several ligaments. The actions of these muscles on the cartilages and ligaments modulate the tension and positioning of the vocal folds, thus permitting variations in the pitch of the sound being produced. The lumen of the **larynx** is subdivided into three compartments:

- **vestibule**,
- **ventricle**, and
- **infraglottic cavity**.

The last named region is continuous with the lumen of the trachea, a structure supported by 15 to 20 horseshoe-shaped segments of **hyaline cartilage**, called **C-rings**, whose open ends, bridged by smooth muscle fibers (trachealis muscle), face toward the back of the body**.** The **perichondria** of succeeding C-rings are connected to each other thereby permitting the ability of the trachea to stretch during inhalation. The tracheal lumen is lined by a **respiratory epithelium** composed of various cell types, namely, goblet cells, basal cells, ciliated cells, brush cells, and DNES cells. The trachea subdivides into the two primary bronchi that lead to the right and the left lungs.

Intrapulmonary Region

The intrapulmonary region is composed of **intrapulmonary bronchi** (secondary bronchi) whose walls are supported by irregular plates of hyaline cartilage.

- Each intrapulmonary bronchus gives rise to several **bronchioles**, tubes of decreasing diameters that do not possess a cartilaginous supporting skeleton.

- The epithelial lining of the larger bronchioles is ciliated with a few goblet cells, but those of smaller bronchioles are simple columnar, with goblet cells being replaced by **club cells** (also known as **Clara cells**). These club cells manufacture **club cell secretory protein** believed to protect the epithelial lining as well as a **surfactant-like substance** that helps prevent these flimsy conduits from collapsing by reducing surface tension. Moreover, the thickness of their walls also decreases, as does the luminal diameter.
- The last region of the conduction portion is composed of **terminal bronchioles** whose mucosa is further decreased in thickness and complexity. The patency of those airways whose walls do not possess a cartilaginous support is maintained by elastic fibers that radiate from their periphery and intermingle with elastic fibers emanating from nearby structures. During inspiration, these elastic fibers become stretched, thereby keeping open the lumina of air conduits that are not supported by cartilage in their walls.

Respiratory Portion of the Respiratory System

The respiratory portion of the respiratory system begins with branches of the terminal bronchiole, known as **respiratory bronchioles** (see Graphic 12-2 and Table 12-1)**.** These are very similar to terminal bronchioles except that they possess outpocketings known as **alveoli**, structures whose thin walls permit gaseous exchange. Respiratory bronchioles lead to alveolar ducts, each of which ends in an expanded region, known as an **atrium** that leads to several **alveolar sacs**, with each alveolar sac being composed of a number of alveoli. The epithelium of alveolar sacs and alveoli is composed of two types of cells:

- highly attenuated **type I pneumocytes**, which form much of the lining of the alveolus and alveolar sac, and
- **type II pneumocytes**, cells that manufacture **surfactant**, a phospholipid composed mostly of **phosphatidylglycerol**, **dipalmitoylphosphatidylcholine**, and **surfactant apoproteins** that reduces surface tension.

Associated with the respiratory portion of the lungs is an extremely rich capillary network, supplied by the pulmonary arteries and drained by the pulmonary veins.

- The capillaries invest each alveolus, and their highly attenuated

nonfenestrated, continuous endothelial cells closely approximate the type I pneumocytes.

- In fact, in many areas, the basal laminae of the type I pneumocytes and endothelial cells fuse into a single basal lamina, providing for a minimal blood–air barrier, thus facilitating the exchange of gases. Therefore, the **blood–air barrier** is composed of the attenuated endothelial cell of the capillary, the two combined basal laminae, the attenuated type I pneumocyte, and the surfactant and fluid coating of the alveolus (Table 12-2).

Table 12-2 Components of the Blood–Air Barrier

Endothelial Component	Endothelial and Pneumocyte Component	Pneumocyte Component
Attenuated endothelial cell	Combined basal laminae	Attenuated pneumocyte I Surfactant and fluid coating of the alveolus

Since each lung contains about 300 million alveoli with a total surface area of approximately 70 m^2, these small spaces that crowd against each other are separated from one another by walls of various thicknesses known as **interalveolar septa**.

- The thinnest of these portions often presents communicating **alveolar pores (of Kohn)**, whereby air may pass between alveoli.
- A somewhat thicker septum may possess intervening connective tissue elements that may be as slender as a capillary with its attendant basal lamina, or it may have collagen and elastic fibers as well as smooth muscle fibers and connective tissue cells.
- Macrophages, known as **dust cells**, are often noted in interalveolar septa.
    - These dust cells are derived from monocytes and enter the lungs via the bloodstream.
    - Here they mature and become extremely efficient scavengers. It is believed that dust cells are the most numerous of all cell types present in the lungs, even though they are eliminated from the lungs at a rate of 50 million per day.
    - Although it is not known whether they actively migrate to the bronchioles or reach it via fluid flow, it is known that they are transported from there within the mucus layer, via ciliary action of the respiratory epithelium, into the pharynx.

- Once they reach the pharynx, they are either expectorated or swallowed.

Histophysiology

I. MECHANISM OF OLFACTION

The sensory cells of the olfactory epithelium are bipolar neurons whose receptor ends are modified **cilia** that extend into the overlying mucus and whose axons go through the cribriform plate at the roof of the nasal cavity to enter the floor of the cranial cavity to synapse with mitral cells of the olfactory bulb.

- **Odorant-binding proteins** (integral membrane proteins that are **odorant receptors**) lying within the plasma membrane of the cilia are sensitive to molecules of specific odor groups, where each of these molecules is known as an **odorant**.
  - When odorants bind to a threshold number of their corresponding odorant receptors, one of two possibilities occurs.
    - The receptor itself may be a **gated ion channel**, and upon binding the odorant, the ion channel opens.
    - The receptor activates **adenylate cyclase**, causing the formation of cAMP, which, in turn, facilitates the opening of ion channels.
  - In either case, opening of the ion channel results in ion flow into the cell with subsequent **depolarization** of the plasmalemma, and the olfactory cell becomes **excited**.
  - The action potentials generated by the depolarizations of the olfactory cells are transmitted, via synaptic contacts, to a **glomerulus**, which is a specific group of **mitral cells** within the olfactory bulbs.
  - Approximately 2,000 olfactory neurons, each reacting to the same (or similar) odorants, form synapses with each glomerulus.
  - However, a single odorant may bind to a number of olfactory neurons that in turn may form synapses with mitral cells of a number of glomeruli. This permits the discernment of various odors that resemble each other (such as the odor of oranges and grapefruits).

- The axons of the mitral cells form the olfactory tract, which transmits signals to the amygdala of the brainstem, and from there, the information is delivered to the olfactory cortex. It is now believed that humans have the ability to discern as many as one trillion different scents.

II. RESPIRATORY EPITHELIUM

The tracheal lumen is lined by a pseudostratified ciliated columnar epithelium, known as respiratory epithelium that is separated from the underlying fibroelastic connective tissue, the lamina propria, by a basement membrane. This epithelium is composed of various cell types, namely, goblet cells, ciliated cells, basal cells, brush cells, serous cells, and DNES cells.

- **Goblet cells** constitute about 30% of the epithelial cells. Goblet cells are unicellular glands that produce **mucinogen**, a mucous substance that is released onto the wet epithelial surface where it becomes hydrated to form **mucin**. Once particular substances located in the tracheal lumen are intermixed with mucin, that viscous material becomes known as **mucus**.
- **Ciliated cells** also compose about 30% of the cell population. They are tall, ciliated cells whose cilia sweep the mucus toward the larynx.
- **Basal cells** also constitute approximately 30% of the epithelial cell population. They are regenerative cells that function in replacing the epithelial lining of the trachea.
- **Brush cells** form only 3% of the cell population of the respiratory epithelium. They possess small mucinogen-containing granules in their cytoplasm and long microvilli that reach into lumen of the trachea. Brush cells may have neurosensory functions or they may be defunct goblet cells that released their mucinogen.
- **Serous cells** are tall, columnar cells whose cytoplasm houses small vesicles containing a serous secretion whose function is not understood. Serous cells form 3% of the epithelial cell population.
- **DNES cells** constitute 3% to 4% of the epithelial cell population, and they form polypeptide hormones that they store in small granules localized in their basal cytoplasms. When released, these hormones may act locally (paracrine hormones) or at a distance (hormones) to regulate respiratory functions. Nerve fibers often contact many of these DNES cells, to form

structures, known as **pulmonary neuroepithelial bodies**, that by monitoring local hypoxic conditions can alert the brain's respiratory center to increase respiration.

III. MECHANISM OF RESPIRATION

The process of inspiration requires energy, in that it depends on the contraction of the **diaphragm** and elevation of the **ribs**, increasing the size of the **thoracic cavity**. Since the **visceral pleura** adheres to the lungs and is separated from the **parietal pleura** by the pleural cavity, that cavity is also enlarged, reducing the pressure within it. Since the pressure in the enlarged pleural cavities is less than the atmospheric pressure in the lungs, air enters the lungs and they as well as their **elastic fiber** networks become stretched, and the volume of the pleural cavity is reduced.

The process of expiration does not require energy, since it is dependent on **relaxation** of the muscles responsible for inspiration as well as on relaxation of the stretched **elastic fibers** of the expanded lungs, which return to their **resting length**. As the muscles relax, the volume of the thoracic cage decreases, increasing the pressure inside the lung, which exceeds atmospheric pressure. The additional force of the elastic fibers returning to their resting length drives air out of the lungs.

IV. MECHANISM OF GASEOUS EXCHANGE

The partial pressures of O_2 and CO_2 are responsible for the uptake or release of these gases by red blood cells. Since cells convert O_2 to CO_2 during their metabolism, the partial pressure of CO_2 is high in tissues, and this gas is preferentially taken up by red blood cells. Simultaneously, they release oxygen. The converse is true in the lungs, where O_2 is taken up by red blood cells and CO_2 is released. The movement of these gases occurs by **passive diffusion** due to the partial pressures of oxygen and carbon dioxide in the alveolar spaces of the lung and in the blood.

The process in the body is similar to the process in the alveoli of the lungs. CO_2 released by cells of the body crosses the capillary endothelium and is dissolved in the blood. About 10% of the dissolved carbon dioxide then remains in the blood and 80% diffuses into the cytosol of the red blood cells.

Approximately 20% of the *original* volume of CO_2 binds to the heme portion of the hemoglobin molecule, and the remaining 70% forms **carbonic acid**, **H_2CO_3**, catalyzed by the activity of the **carbonic anhydrase** within the erythrocyte cytosol. The carbonic acid dissociates into H^+ and HCO_3^-; the H+ ion binds to the hemoglobin molecule and the **HCO_3^-** diffuses back into the blood to be replaced by **Cl^-** to reestablish electrical neutrality—a process known as the **chloride shift**.

Once in the lungs, the CO_2-rich blood loses its carbon dioxide, which enters the lumina of the alveoli. This process is the mirror image of the mechanism that occurred in the body. **HCO_3^-** diffuses from the blood into the red blood cells, making the cytosol more negative and prompting Cl^- ions to leave the red blood cells (a process known as **chloride shift**) in order to reestablish electrical neutrality. The H^+ and HCO_3^- ions form **carbonic acid**, which, catalyzed by **carbonic anhydrase**, breaks down into **CO_2** and **H_2O**. The carbon dioxide leaves the erythrocytes and enters the blood, and because the concentration of CO_2 in the alveolar spaces of the lung is much less than in the blood, carbon dioxide passively diffuses into the alveolar lumina to be exhaled.

CLINICAL CONSIDERATIONS

Hyaline Membrane Disease

Hyaline membrane disease is frequently observed in premature infants who lack adequate amounts of pulmonary surfactant. This disease is characterized by **labored breathing**, since a high alveolar surface tension, caused by inadequate levels of surfactant, makes it difficult to expand the alveoli. The administration of glucocorticoids prior to birth can induce synthesis of surfactant, thus circumventing the appearance of the disease.

Cystic Fibrosis

Although cystic fibrosis is viewed as a disease of the lungs, it is really a hereditary condition that alters the secretions of a number of glands, such as the liver, pancreas, salivary glands, sweat glands, and glands of the reproductive system. In the case of the lungs, liver, pancreas, and the intestines, the mucous secretions become abnormally thickened and block the lumina of these organs. In the respiratory system, the walls of the bronchioles thicken with the

progression of the disease, areas of the lung become constricted, the thick secretions in the airways become infected, the lungs cease to function, and death ensues. In the most common type of cystic fibrosis, individuals possess two copies of the defective gene that code for altered ion channels, known as **cystic fibrosis transmembrane conductance regulator** (**CFTR**). In normal cells, the CFTR is embedded in the cell membrane and allows Cl^- ions to leave the cell, which decreases the salt concentration inside the cell, causing water molecules to also leave the cell. The water molecules then dilute the mucus that builds up outside the cell. The mucus can then be cleared from the extracellular space. In mutated cells, the defective CFTR either is destroyed by the cell's proteasome system or is embedded in the cell membrane but remains shut so that Cl^- ions cannot leave the cell. Consequently, water does not leave the cell and the mucus becomes abnormally thick and viscous and cannot be cleared from the extracellular space. In the case of the small respiratory and terminal bronchioles as well as the larger elements of the conducting system of the respiratory system become clogged with mucus and the individual is unable to respire, succumbs to infections, a dies. Prior to the availability of antibiotics, most children with cystic fibrosis died in the first few years of life. However, with current treatment, the median survival rate is 37 years of age.

Emphysema

Emphysema is a disease that results from **destruction of alveolar walls** with the consequent formation of large cyst-like sacs, reducing the surface available for gas exchange. Emphysema is marked by **decreased elasticity** of the lungs, which are unable to recoil adequately during expiration. It is associated with exposure to **cigarette smoke** and other substances that inhibit α1-antitrypsin, a protein that normally protects the lungs from the action of elastase produced by alveolar macrophages. **Panacinar emphysema** is a form of emphysema characterized by a uniform damage to the respiratory bronchiole, alveolar ducts, alveolar sacs, and alveoli. The alveolar septa are almost completely destroyed and the lung tissue takes on a lacy appearance frequently referred to as “cotton candy lung.”

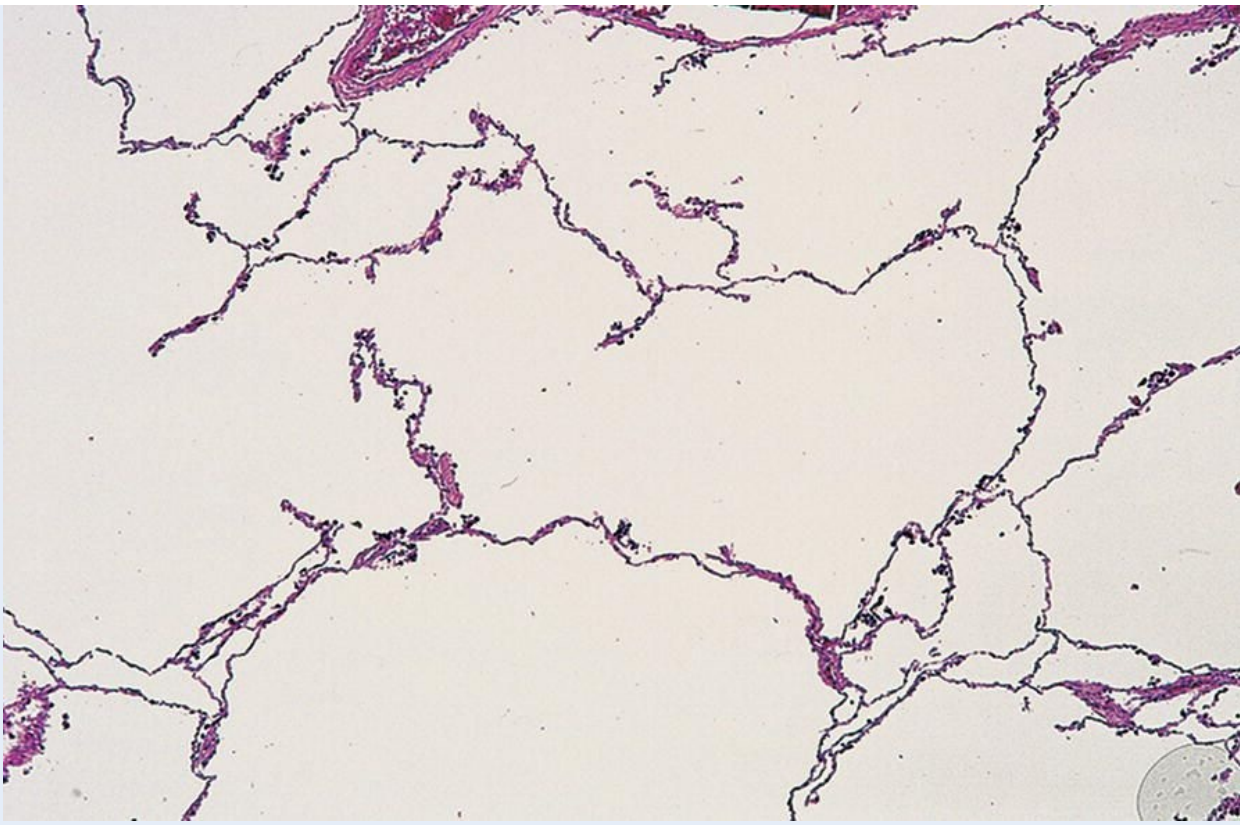

This figure is from the lung of a patient who had panacinar emphysema. Note the large airspaces and the absence of alveolar septa and the limited number of alveolar walls. (Reprinted from Rubin E, Strayer DS, et al., eds. Rubin's Pathology. Clinicopathologic Foundations of Medicine, 7th ed. Baltimore: Lippincott Williams & Wilkins, 2014. p. 710, with permission.)

Bronchial Asthma

Bronchial asthma is a condition in which the bronchi become partially and reversibly obstructed by airway spasm (**bronchoconstriction**), mast cell–induced inflammatory response to allergens and/or other stimuli that would not affect a normal lung and the formation of excess mucus. Some of the most characteristic alterations are the hypertrophy of the bronchial smooth muscle coat as well as the increase in the submucosal mucous glands. Moreover, the epithelium loses its pseudostratified ciliated characteristic and assumes a squamous metaplastic appearance with an increase in basal cell and goblet cell numbers. The basal lamina is also increased in thickness and the submucosa is edematous and infiltrated by eosinophils and other leukocytes. Asthma attacks vary with the individual; in some it is hardly noticed, whereas in others shortness of breath is very evident and wheezing accompanies breathing out. Most individuals who suffer from asthmatic conditions use nebulizers

containing bronchodilators, such as albuterol, to relieve the attack.

This figure is from the lung of a patient who died of asthma. Note that the lumen of the bronchus is obstructed by a mucous plug. The *arrow* indicates smooth muscle hyperplasia characteristic in advanced cases of asthma. (Reprinted from Rubin E, Strayer DS, et al., eds. Rubin's Pathology. Clinicopathologic Foundations of Medicine, 7th ed. Baltimore: Lippincott Williams & Wilkins, 2014. p. 713, with permission.)

Pneumonia

Pneumonia is a possibly lethal infection of the alveoli and the connective tissue elements of the lungs. In the United States, of the 2 million people who contract pneumonia annually, approximately 40,000 to 70,000 succumb to this disease. The infection is more dangerous to patients who are immunocompromised and/or suffering from chronic diseases. In developing countries, pneumonia and diarrhea-induced dehydration are the two most significant causes of death. There are numerous types of pneumonia depending on the causative agents, namely, bacterial, viral, or fungal, and the organism either is inhaled into the lungs or enters the lungs via the circulatory system. The principal diagnostic features of pneumonia are productive coughs, fever, chills, shallow breathing, hearing rasping sounds amplified by stethoscopes, and the presence of white foci in the lung as observed on chest x-rays.

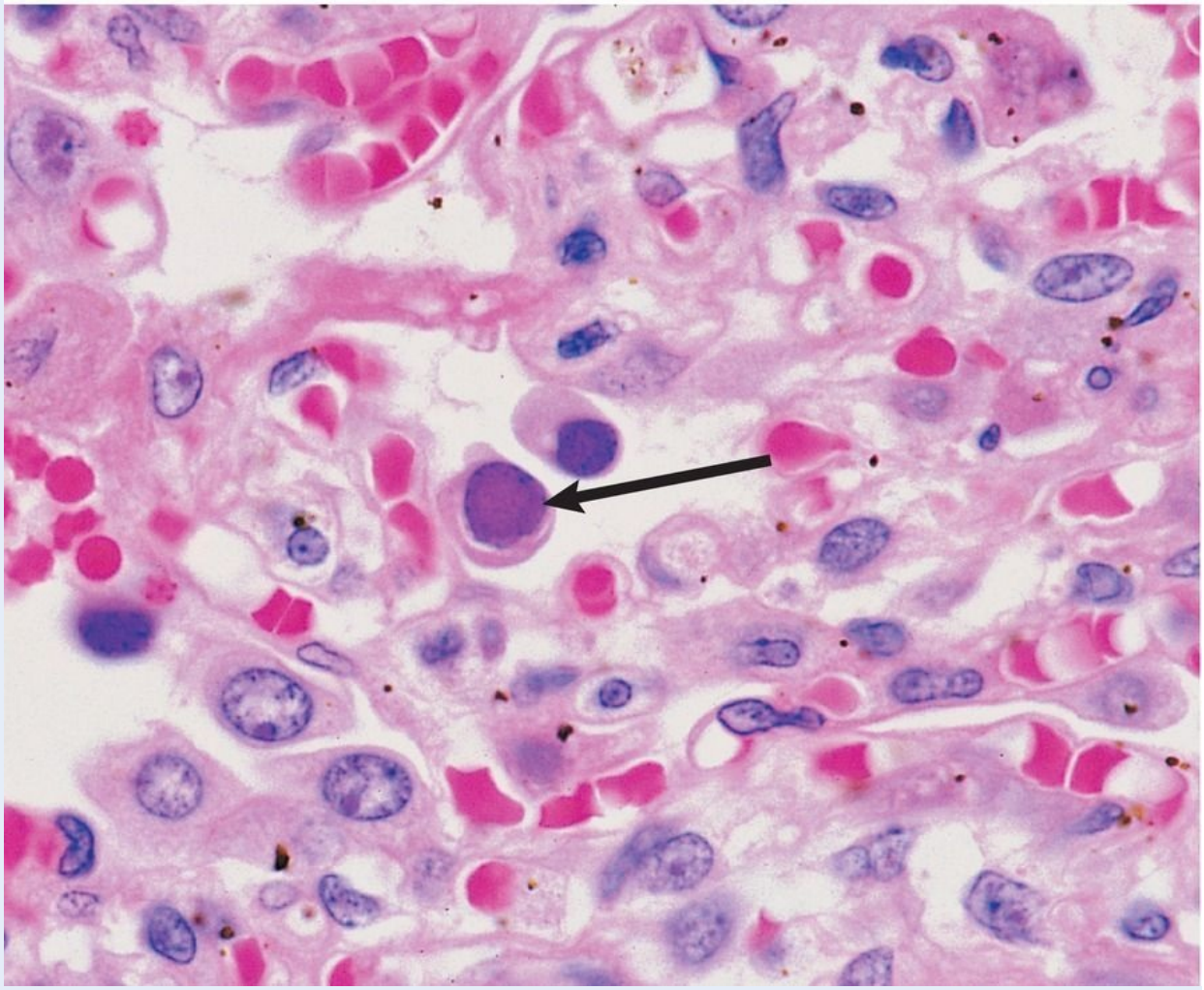

This figure is from the lung of a patient with adenovirus pneumonia. Note that the lumen of the alveolus houses cells with basophilic nuclear inclusions. These cells are referred to as “smudge cells” (*arrow*) and are characterized by a thin rim of cytoplasm surrounding the nucleus housing the basophilic inclusion. (Reprinted from Rubin E, Strayer DS, et al., eds. Rubin's Pathology. Clinicopathologic Foundations of Medicine, 7th ed. Baltimore: Lippincott Williams & Wilkins, 2014. p. 698, with permission.)

GRAPHIC 12-1 Conducting Portion of Respiratory System

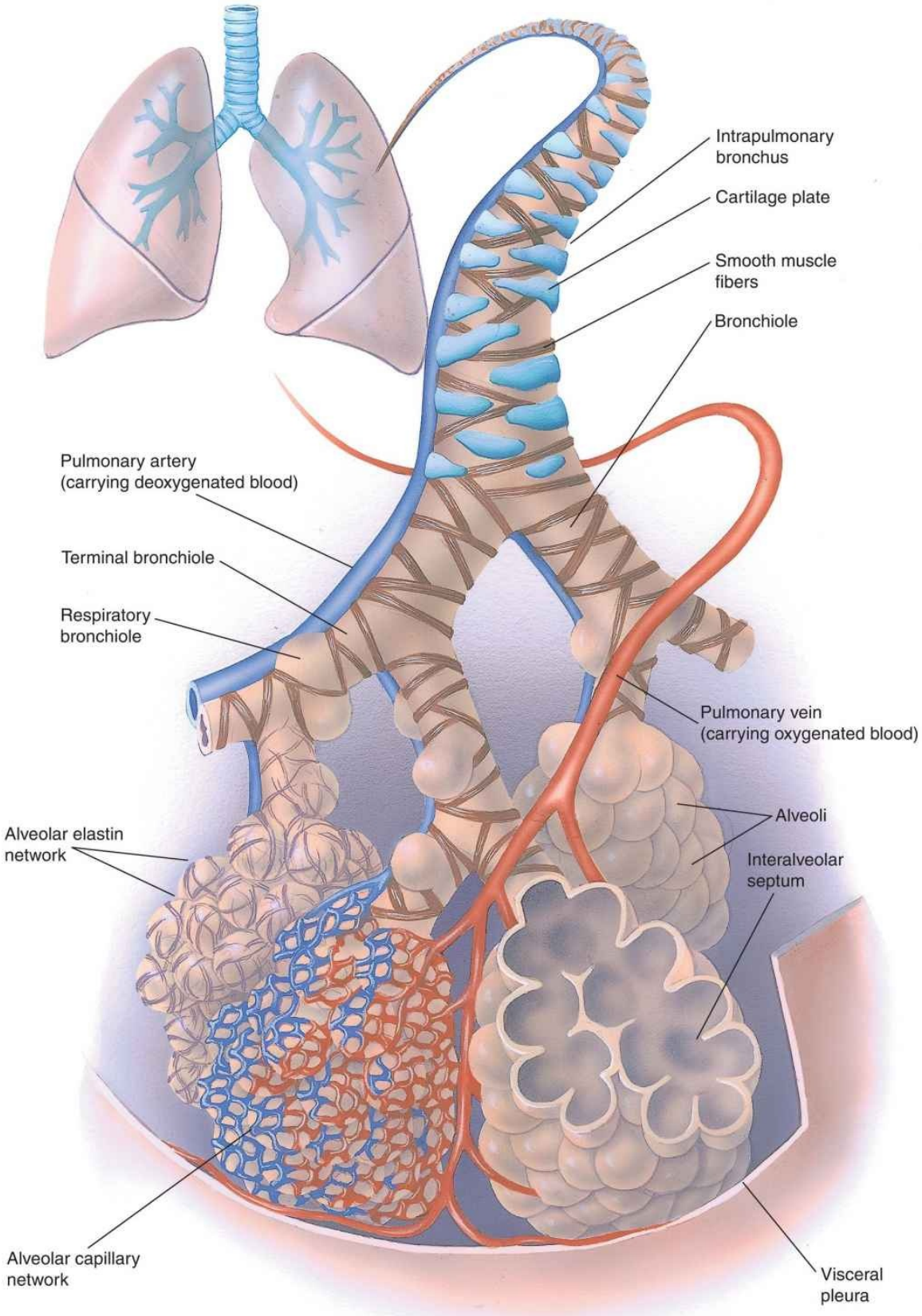
Intrapulmonary bronchus
Cartilage plate
Smooth muscle fibers
Bronchiole
Pulmonary artery (carrying deoxygenated blood)
Terminal bronchiole
Respiratory bronchiole
Pulmonary vein (carrying oxygenated blood)
Alveoli
Alveolar elastin network
Interalveolar septum
Alveolar capillary network
Visceral pleura

GRAPHIC 12-2 Respiratory Portion of Respiratory System

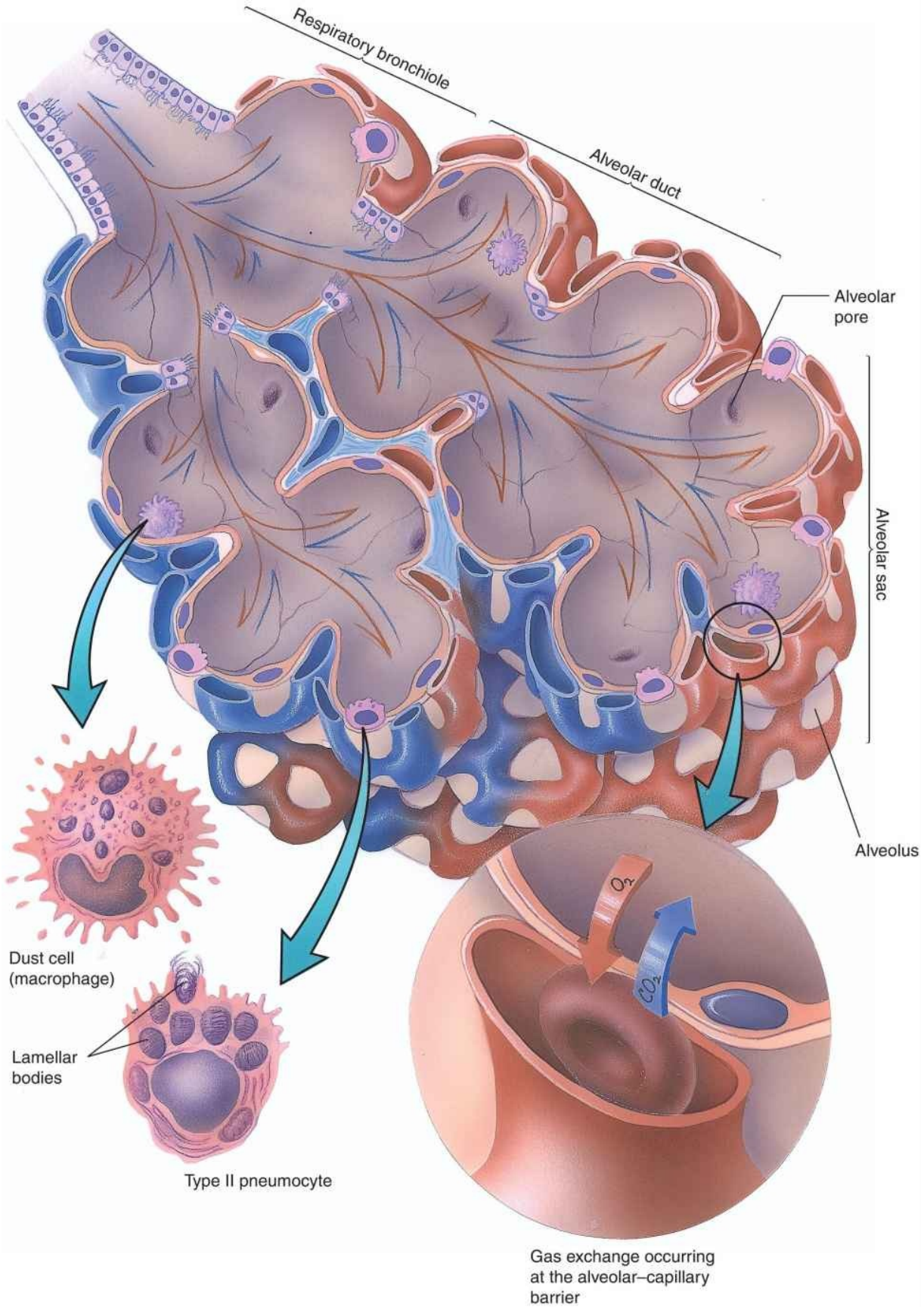
Respiratory bronchiole
Alveolar duct
Alveolar pore
Alveolar sac
Alveolus
Dust cell (macrophage)
Lamellar bodies
Type II pneumocyte
O_2
CO_2
Gas exchange occurring at the alveolar–capillary barrier

PLATE 12-1 Olfactory Mucosa, Larynx

FIGURE 1 Olfactory area. Human. Paraffin section. ×270.

The olfactory mucosa of the nasal cavity is composed of a thick **olfactory epithelium** (OE) and a **lamina propria** (LP) richly endowed with **blood vessels** (BV), **lymph vessels** (LV), and **nerve fibers** (NF) frequently collected into bundles. The lamina propria also contains **Bowman's glands** (BG), which produce a watery secretion that is delivered onto the ciliated surface by short ducts. The *boxed area* is presented at a higher magnification in Figure 2.

FIGURE 2 Olfactory epithelium. Human. Paraffin section. ×540.

This is a higher magnification of the *boxed area* of the previous figure. The epithelium (OE) is pseudostratified ciliated columnar, whose **cilia** (C) are particularly evident. Although hematoxylin and eosin–stained tissue does not permit clear identification of the various cell types, the positions of the nuclei permit tentative identification. **Basal cells** (BC) are short, and their nuclei are near the basement membrane. **Olfactory cell** (OC) nuclei are centrally located, whereas nuclei of **sustentacular cells** (SC) are positioned near the apex of the cell.

FIGURE 3 Intraepithelial gland. Human. Paraffin section. ×540.

The epithelium of the nasal cavity occasionally displays small, **intraepithelial glands** (IG). Note that these structures are clearly demarcated from the surrounding epithelium. The secretory product is released into the space that is continuous with the **nasal cavity** (NC). The subepithelial **connective tissue** (CT) is richly supplied with **blood vessels** (BV) and **lymph vessels** (LV). Observe the **plasma cells** (PC), characteristic of the subepithelial connective tissue of the respiratory system, which also displays the presence of **glands** (GL).

FIGURE 4 Larynx. l.s. Human. Paraffin section. ×14.

The right half of the larynx, at the level of the **ventricle** (V), is presented in this survey photomicrograph. The ventricle is bounded superiorly by the **ventricular folds** (false vocal cords) (VF) and inferiorly by the **vocal folds** (VoF). The space above the ventricular fold is the beginning of the **vestibule** (Ve) and that below the vocal fold is the beginning of the **infraglottic cavity** (IC). The **vocalis muscle** (VM) regulates the vocal ligament present in the vocal fold. Acini of mucous and seromucous **glands** (GI) are scattered throughout the subepithelial connective tissue. The **laryngeal cartilages** (LC) are also shown to advantage.

KEY

BC	basal cells	**LC**	laryngeal cartilages	**SC**	sustentacular cells
BG	Bowman's glands	**LP**	lamina propria	**V**	ventricle
BV	blood vessels	**LV**	lymph vessels	**Ve**	vestibule
C	cilia	**NC**	nasal cavity	**VF**	ventricular folds
CT	connective tissue	**NF**	nerve fibers	**VM**	vocalis muscle
GI	glands	**OC**	olfactory cells	**VoF**	vocal folds
IC	infraglottic cavity	**OE**	olfactory epithelium		
IG	intraepithelial glands	**PC**	plasma cells		

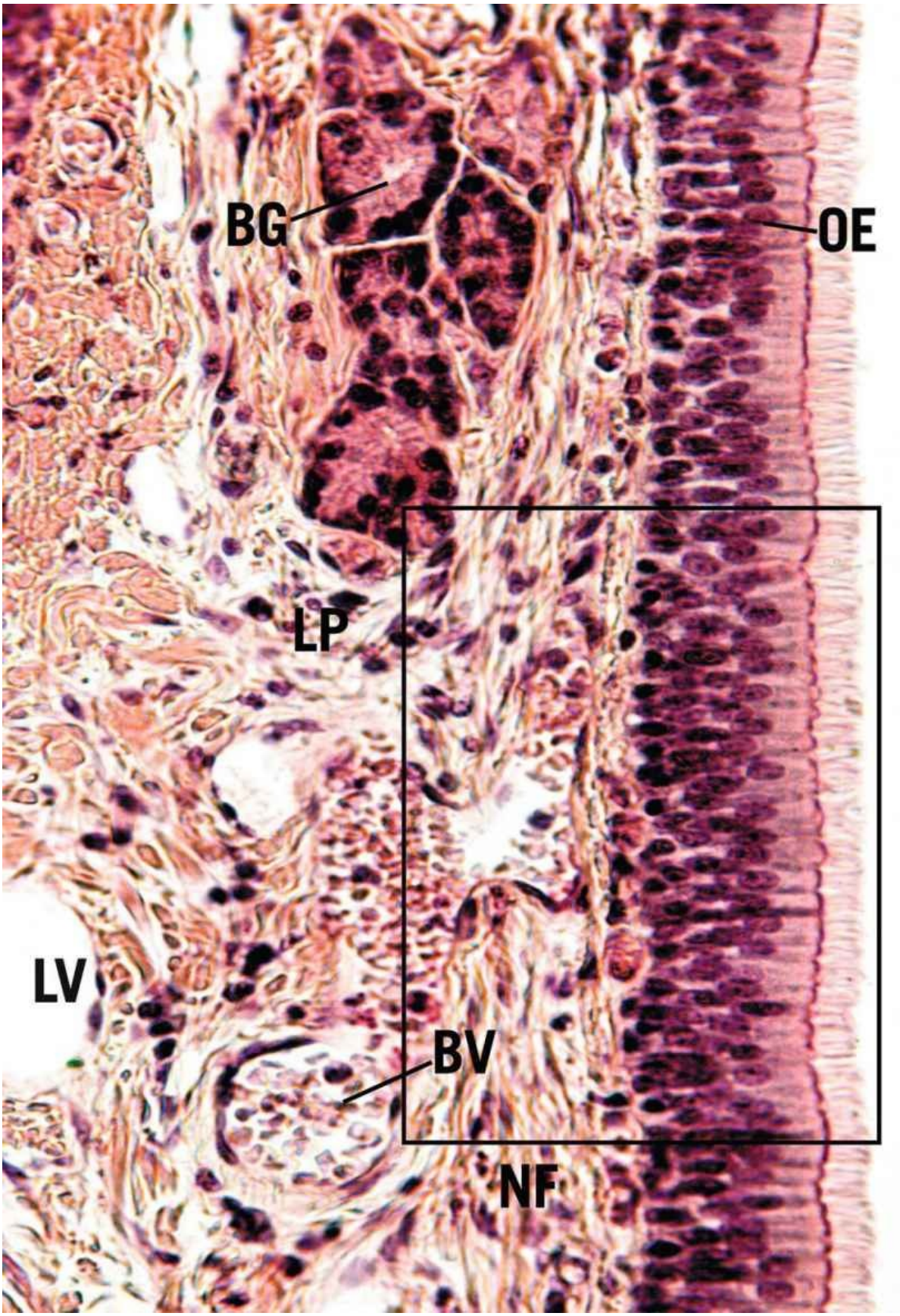
BG
OE
LP
LV
BV
NF

FIGURE 1

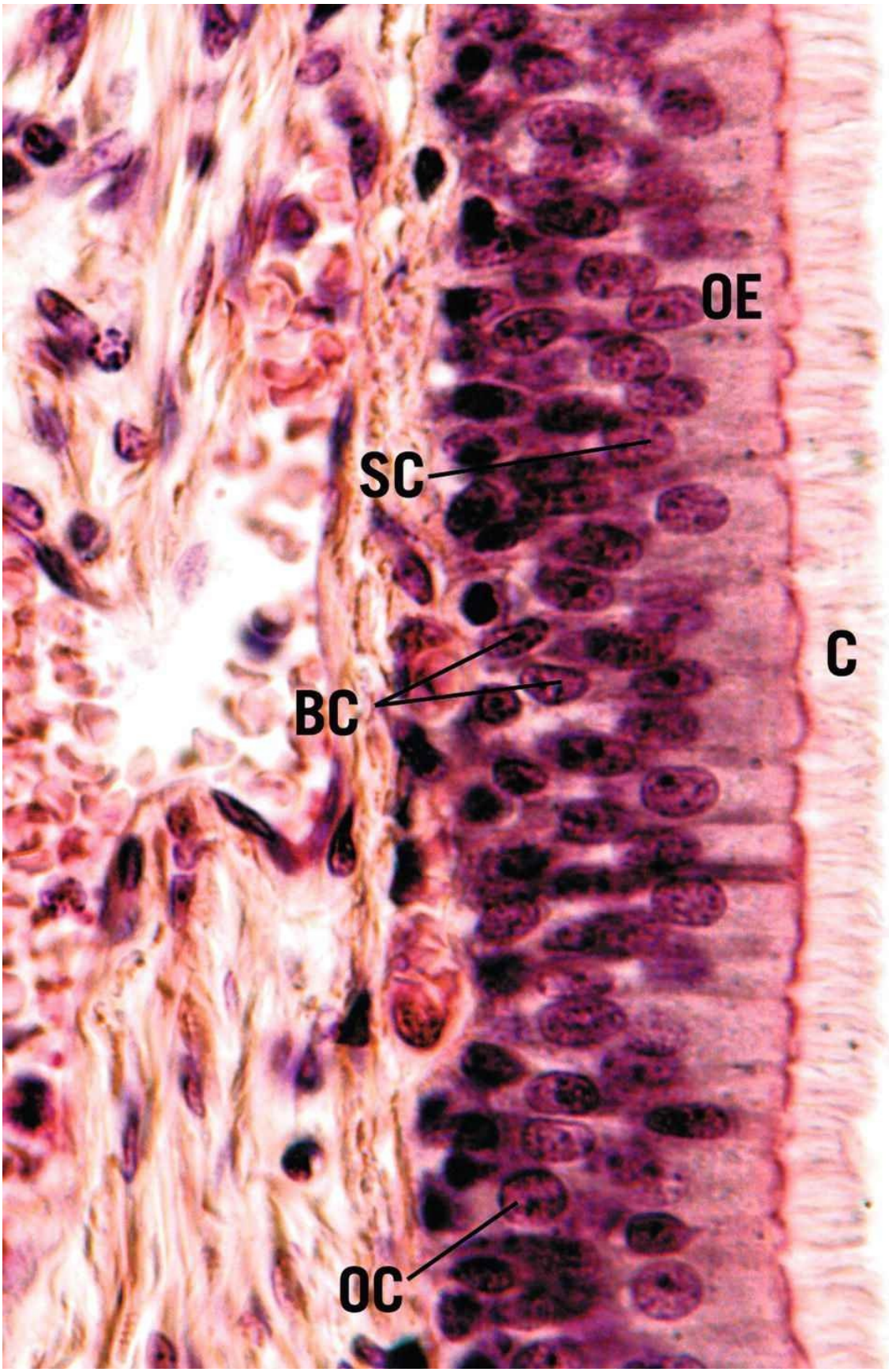
OE
SC
C
BC
OC

FIGURE 2

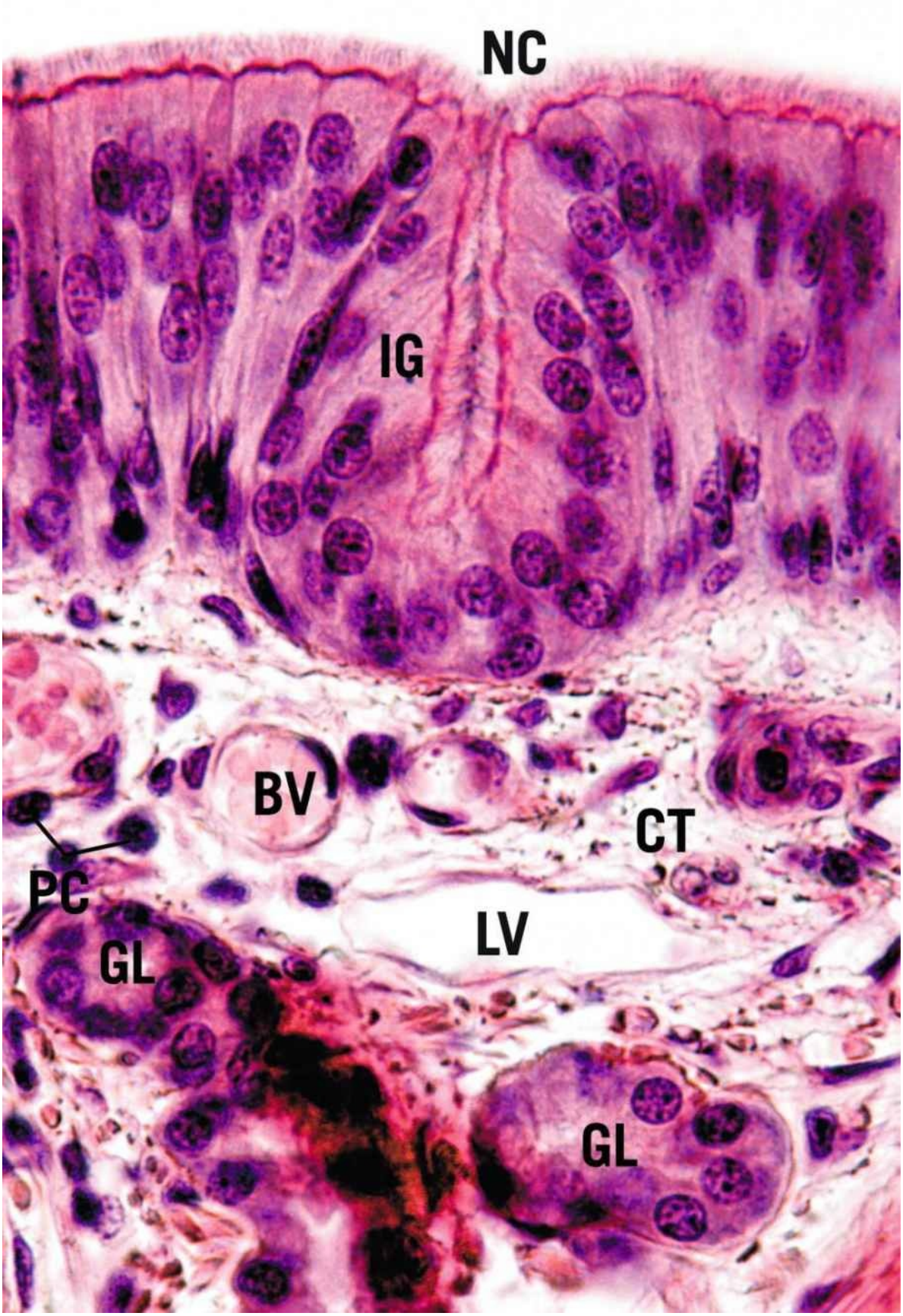
NC
IG
BV
CT
PC
LV
GL
GL

FIGURE 3

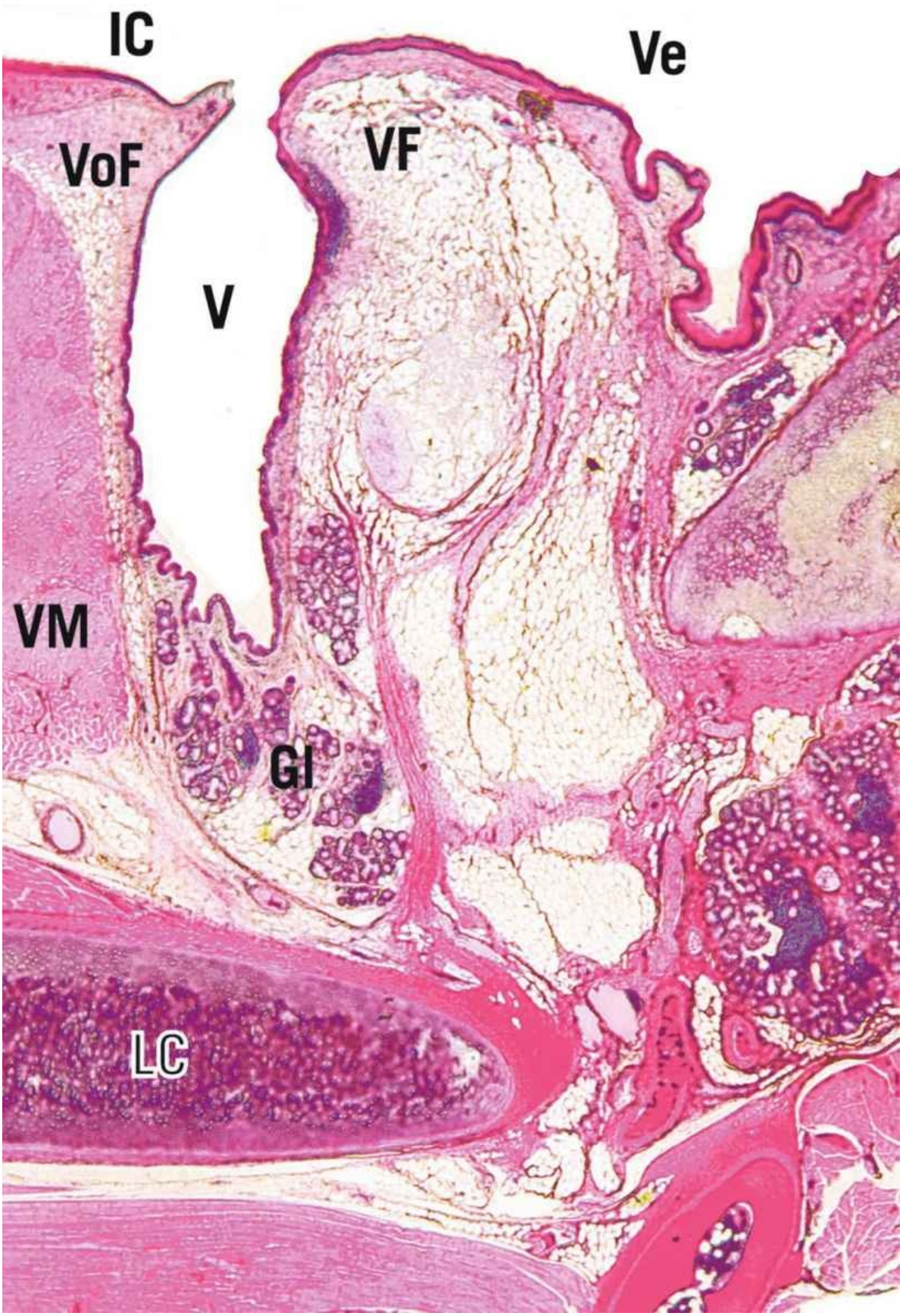
IC
Ve
VoF
VF
V
VM
GI
LC

FIGURE 4

PLATE 12-2 Trachea

FIGURE 1 Trachea. l.s. Monkey. Paraffin section. ×20.

This survey photomicrograph presents a longitudinal section of the **trachea** (Tr) and **esophagus** (Es). Observe that the **lumen** (LT) of the trachea is patent, due to the presence of discontinuous cartilaginous **C-rings** (CR) in its wall. The C-rings of the trachea are thicker anteriorly than posteriorly and are separated from each other by thick, fibrous connective tissue (*arrows*) that is continuous with the perichondrium of the C-rings. The adventitia of the trachea is adhered to the esophagus via a loose type of **connective tissue** (CT), which frequently contains adipose tissue. Note that the **lumen** (LE) of the esophagus is normally collapsed. A region similar to the *boxed area* is presented at a higher magnification in Figure 3.

FIGURE 2 Trachea. l.s. Monkey. Plastic section. ×270.

The trachea is lined by a pseudostratified ciliated columnar **epithelium** (E), which houses numerous **goblet cells** (GC) that actively secrete a mucous substance. The **lamina propria** (LP) is relatively thin, whereas the **submucosa** (SM) is thick and contains **mucous** and **seromucous glands** (GI), whose secretory product is delivered to the epithelial surface via ducts that pierce the lamina propria. The **perichondrium** (Pc) of the hyaline cartilage **C-rings** (CR) merges with the submucosal connective tissue. Note a longitudinal section of a **blood vessel** (BV), indicative of the presence of a rich vascular supply.

FIGURE 3 Trachea. l.s. Monkey. Paraffin section. ×200.

This photomicrograph is a higher magnification of a region similar to the *boxed area* of Figure 1. The pseudostratified, ciliated columnar **epithelium** (E) lies on a basement membrane that separates it from the underlying lamina propria. The

outer extent of the lamina propria is demarcated by an elastic lamina (*arrows*), deep to which is the **submucosa** (SM), containing a rich **vascular supply** (BV). The **C-ring** (CR), with its attendant **perichondrium** (Pc), constitutes the most substantive layer of the tracheal wall. The adventitia of the trachea, which some consider to include the C-ring, is composed of a loose type of connective tissue, housing some **adipose cells** (AC), **nerves** (N), and **blood vessels** (BV). Collagen fiber bundles of the adventitia secure the trachea to the surrounding structures.

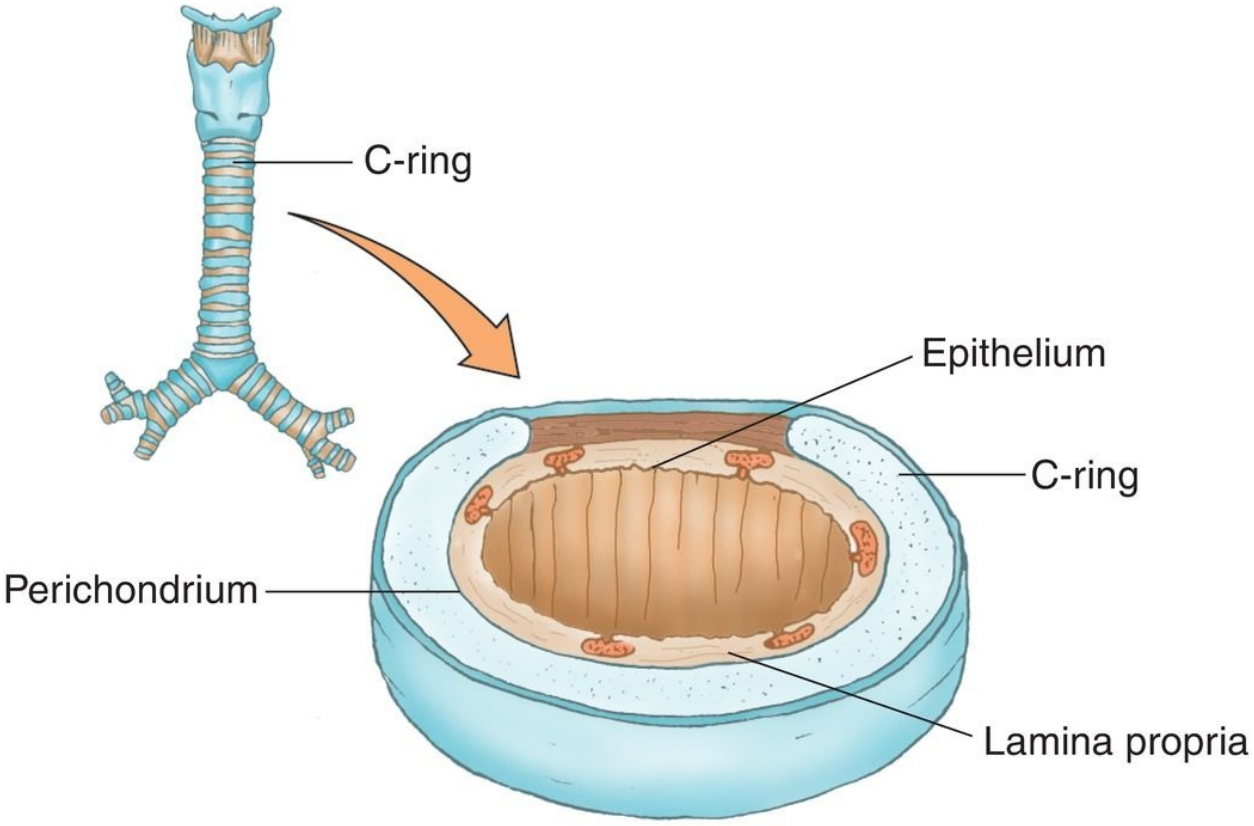

Trachea

KEY

AC	adipose cells	**GC**	goblet cells	**N**	nerves
BV	blood vessels	**GI**	mucous/seromucous glands	**Pc**	perichondrium
CR	C-rings			**SM**	submucosa
CT	connective tissue	**LE**	lumen—esophagus	**Tr**	trachea
E	epithelium	**LP**	lamina propria		
Es	esophagus	**LT**	lumen—trachea		

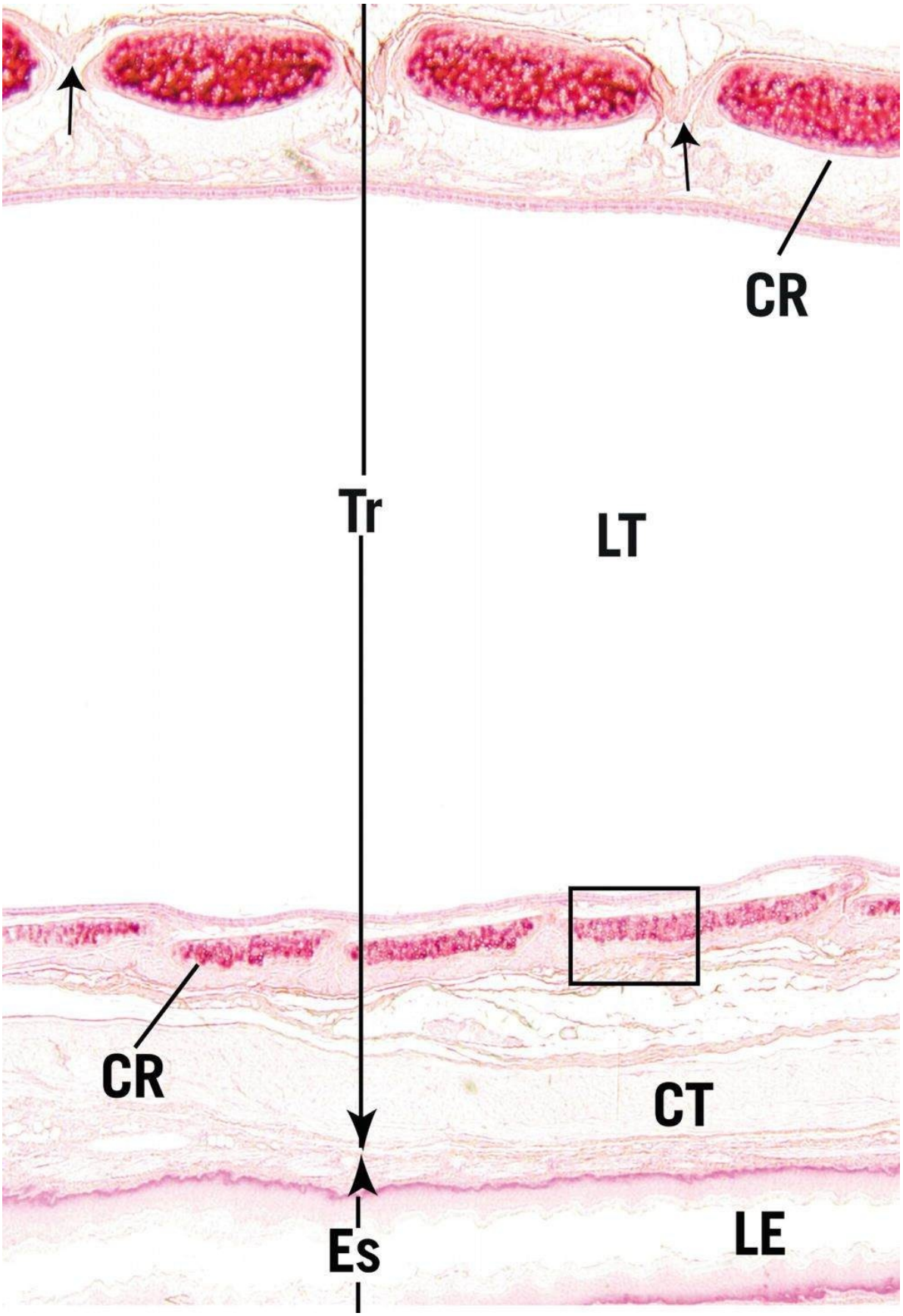
CR
Tr
LT
CR
CT
Es
LE

FIGURE 1

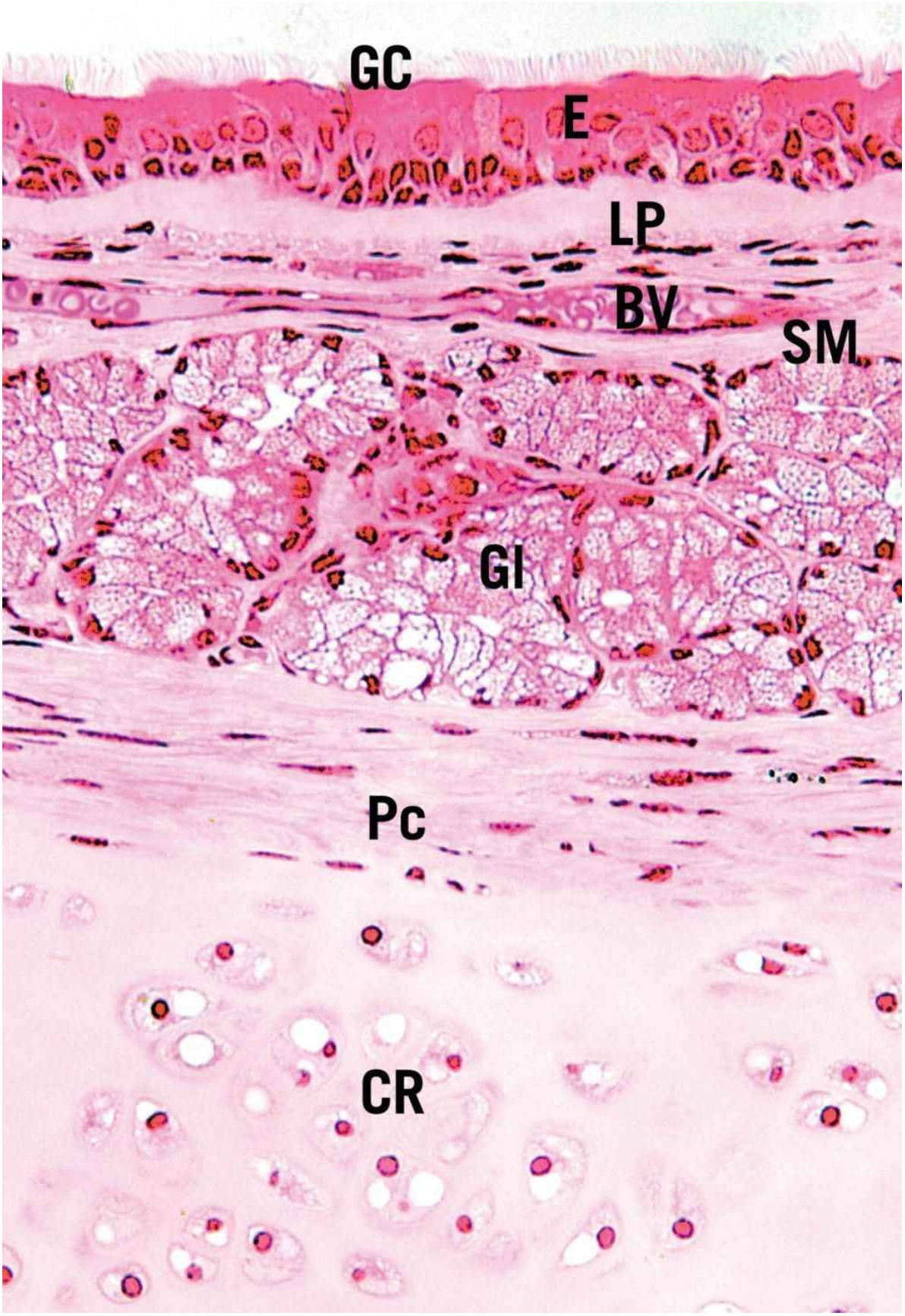
GC
E
LP
BV
SM
GI
Pc
CR

FIGURE 2

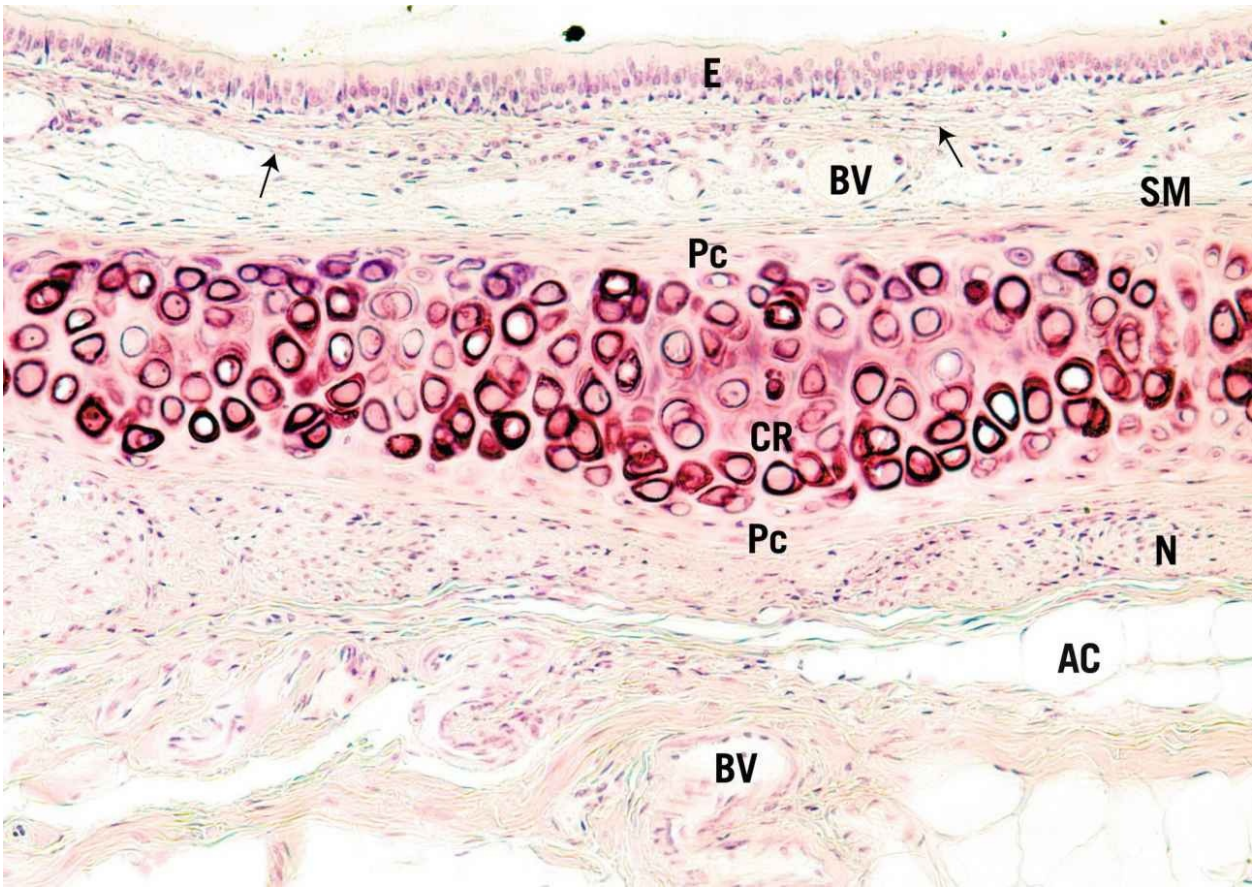

FIGURE 3

PLATE 12-3 Respiratory Epithelium and Cilia, Electron Microscopy

FIGURE 1 Tracheal epithelium. Hamster. Electron microscopy. ×7,782.

The tracheal epithelium of the hamster presents mucus-producing **goblet cells** (GC) as well as **ciliated columnar cells** (CC), whose cilia (*arrows*) project into the lumen. Note that both cell types are well endowed with **Golgi apparatus** (GA), whereas goblet cells are particularly rich in **rough endoplasmic reticulum** (rER). (Courtesy of Dr. E. McDowell.) *Inset*. **Bronchus. Human. Electron microscopy.** ×7,782. The apical region of a ciliated epithelial cell presents both **cilia** (C) and microvilli (*arrow*). (Courtesy of Dr. E. McDowell.)

KEY

C	cilia	**GA**	Golgi apparatus	**rER**	rough endoplasmic reticulum
CC	ciliated columnar cell	**GC**	goblet cell		

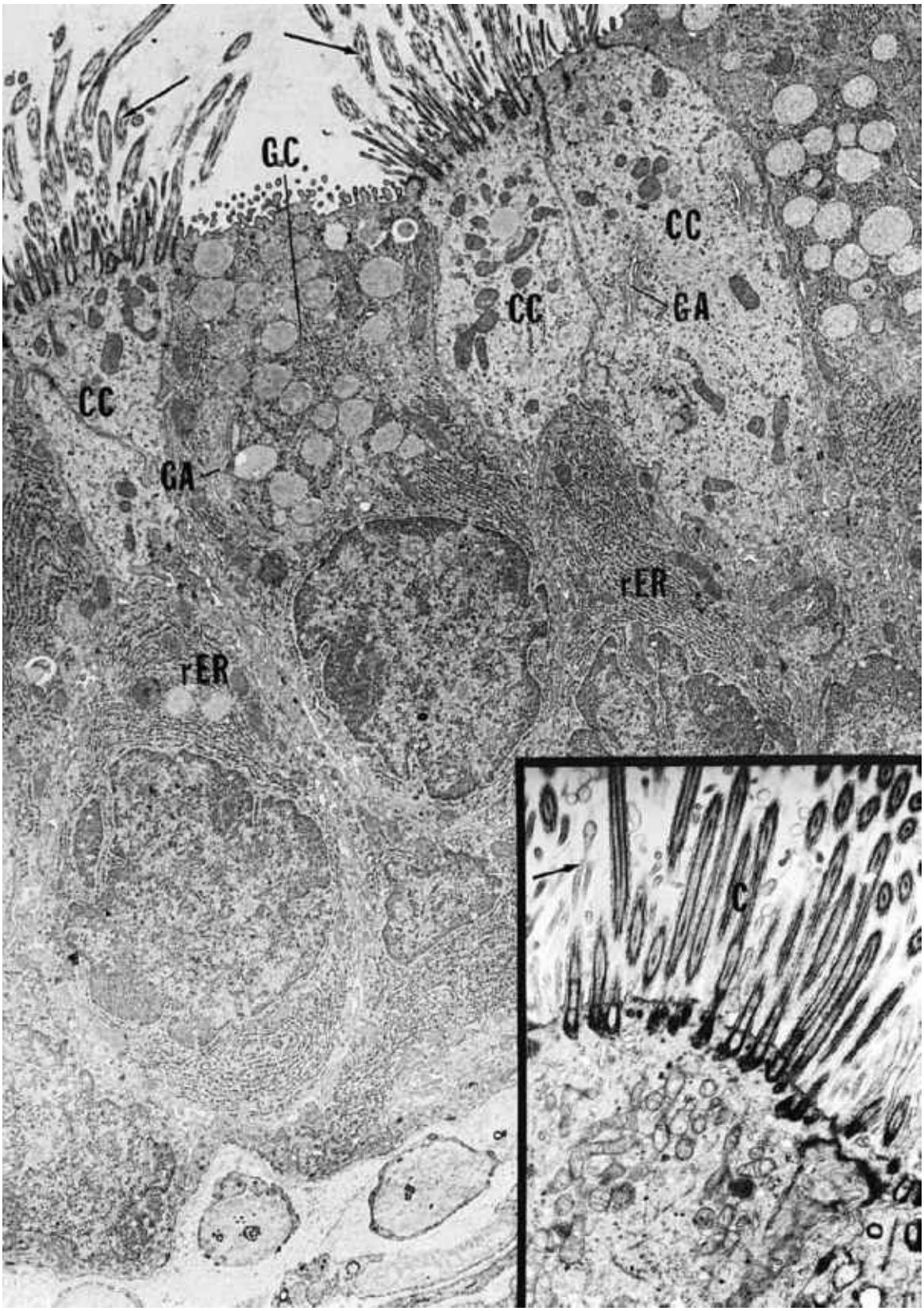

FIGURE 1

PLATE 12-4 Bronchi, Bronchioles

FIGURE 1 Lung. Paraffin section. ×14.

This survey photomicrograph presents a section of a lung that permits the observation of the various conduits that conduct air and blood to and from the lung. The intrapulmonary bronchus (IB) is recognizable by its thick wall, containing plates of **hyaline cartilage** (HC) and **smooth muscle** (Sm). Longitudinal sections of a **bronchiole** (B), **terminal bronchiole** (TB), and **respiratory bronchiole** (RB) are also evident. Smaller bronchioles (*asterisks*) may also be recognized, but their identification cannot be ascertained. *Arrows* point to structures that are probably alveolar ducts leading into alveolar sacs. Several **blood vessels** (BV), branches of the pulmonary circulatory system, may be noted. Observe that **lymphatic nodules** (LN) are also present along the bronchial tree.

FIGURE 2 Intrapulmonary bronchus. x.s. Paraffin section. ×132.

Intrapulmonary bronchi are relatively large conduits for air, whose **lumina** (L) are lined by a typical respiratory **epithelium**. The **smooth muscle** (Sm) is found beneath the mucous membrane, and it encircles the entire lumen. Note that gaps (*arrows*) appear in the muscle layer, indicating that two ribbons of smooth muscle wind around the lumen in a helical arrangement. Plates of **hyaline cartilage** (HC) act as the skeletal support, maintaining the patency of the bronchus. The entire structure is surrounded by **lung tissue** (LT).

FIGURE 3 Bronchiole. x.s. Paraffin section. ×270.

Bronchioles maintain their patent **lumen** (L) without the requirement of a cartilaginous support, since they are attached to surrounding lung tissue by elastic fibers radiating from their circumference. The lumina of bronchioles are lined by simple columnar to simple cuboidal **epithelium** (E), interspersed with **club cells** (CC), depending on the diameter of the bronchiole. The **lamina**

propria (LP) is thin and is surrounded by **smooth muscle** (Sm), which encircles the lumen. Bronchioles have no glands in their walls and are surrounded by **lung tissue** (LT).

FIGURE 4 Terminal bronchioles. x.s. Paraffin section. ×132.

The smallest conducting bronchioles are referred to as **terminal bronchioles** (TB). These have very small diameters, and their lumina are lined with a simple cuboidal **epithelium** (E) interspersed with **club cells** (CC). The connective tissue is much reduced, and the smooth muscle layers are incomplete and difficult to recognize at this magnification. Terminal bronchioles give rise to **respiratory bronchioles** (RB), whose walls resemble those of the terminal bronchioles except that the presence of alveoli permits the exchange of gases to occur. Observe the **alveolar duct** (not labeled) in the lower right-hand corner.

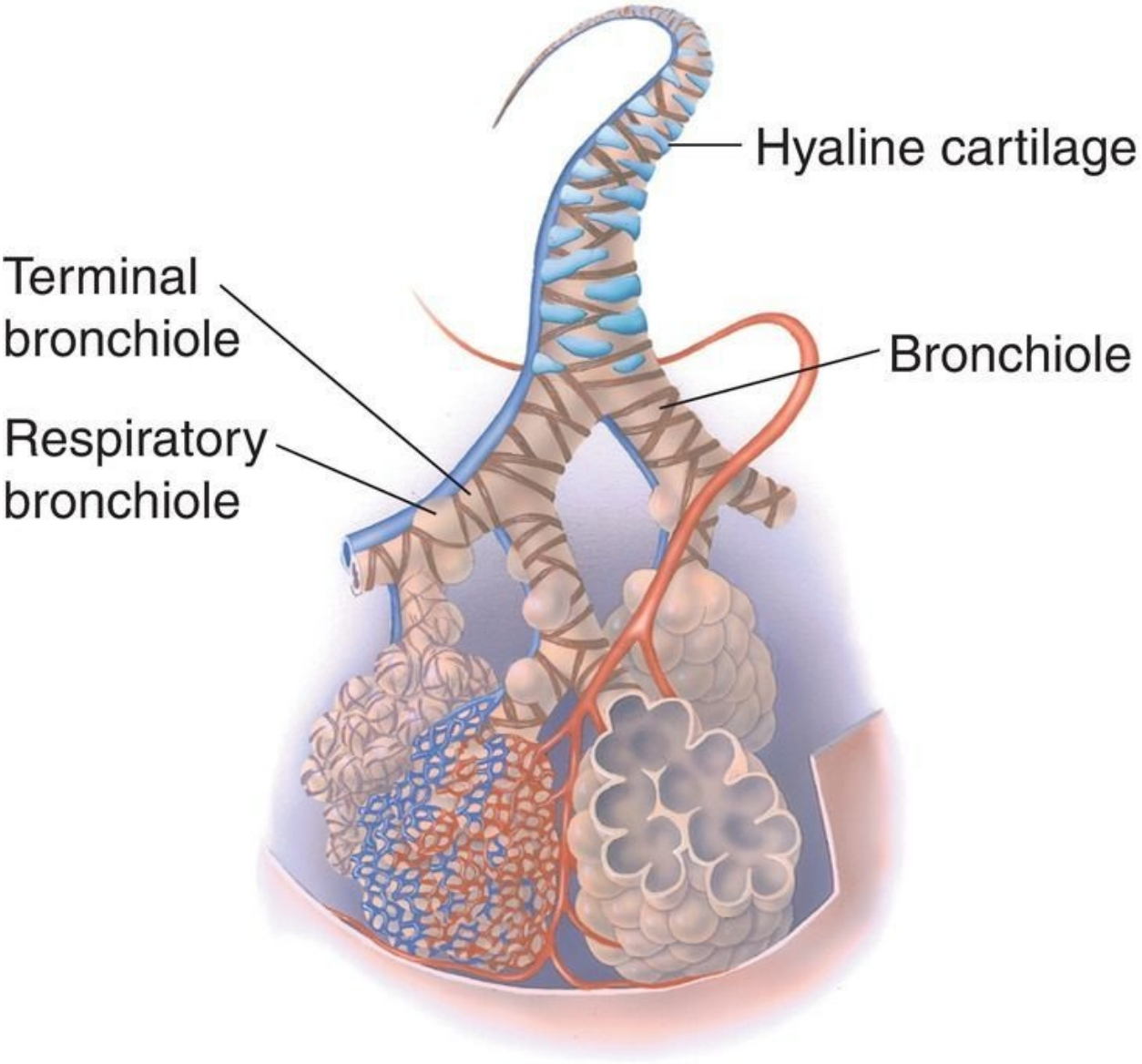

Bronchial system and lung

KEY

B	bronchiole	**IB**	intrapulmonary bronchus	**LT**	lung tissue
BV	blood vessels	**L**	lumen	**RB**	respiratory bronchiole
CC	club cells	**LN**	lymphatic nodule	**Sm**	smooth muscle
E	epithelium	**LP**	lamina propria	**TB**	terminal bronchiole
HC	hyaline cartilage				

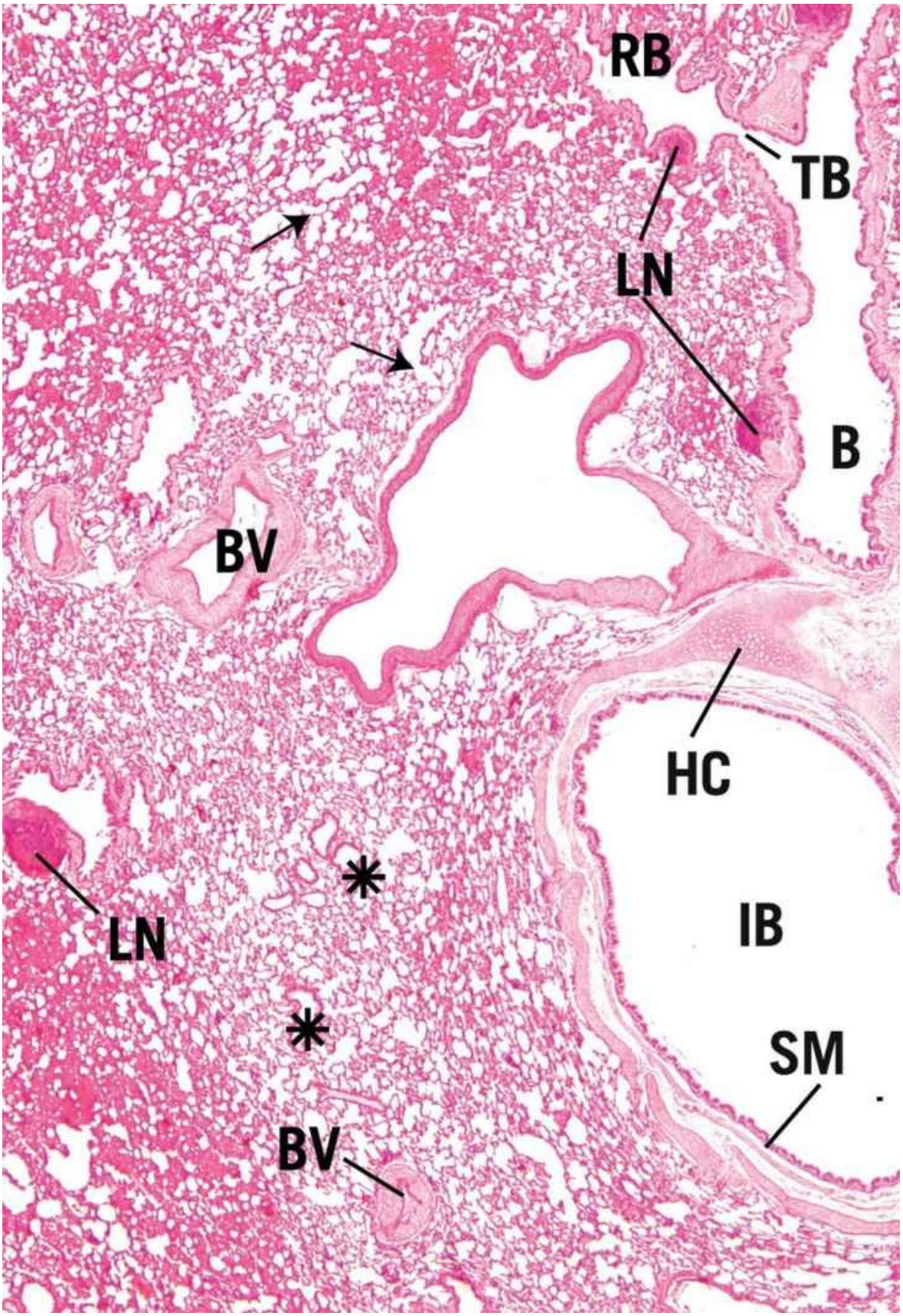
RB
TB
LN
B
BV
HC
LN
IB
SM
BV

FIGURE 1

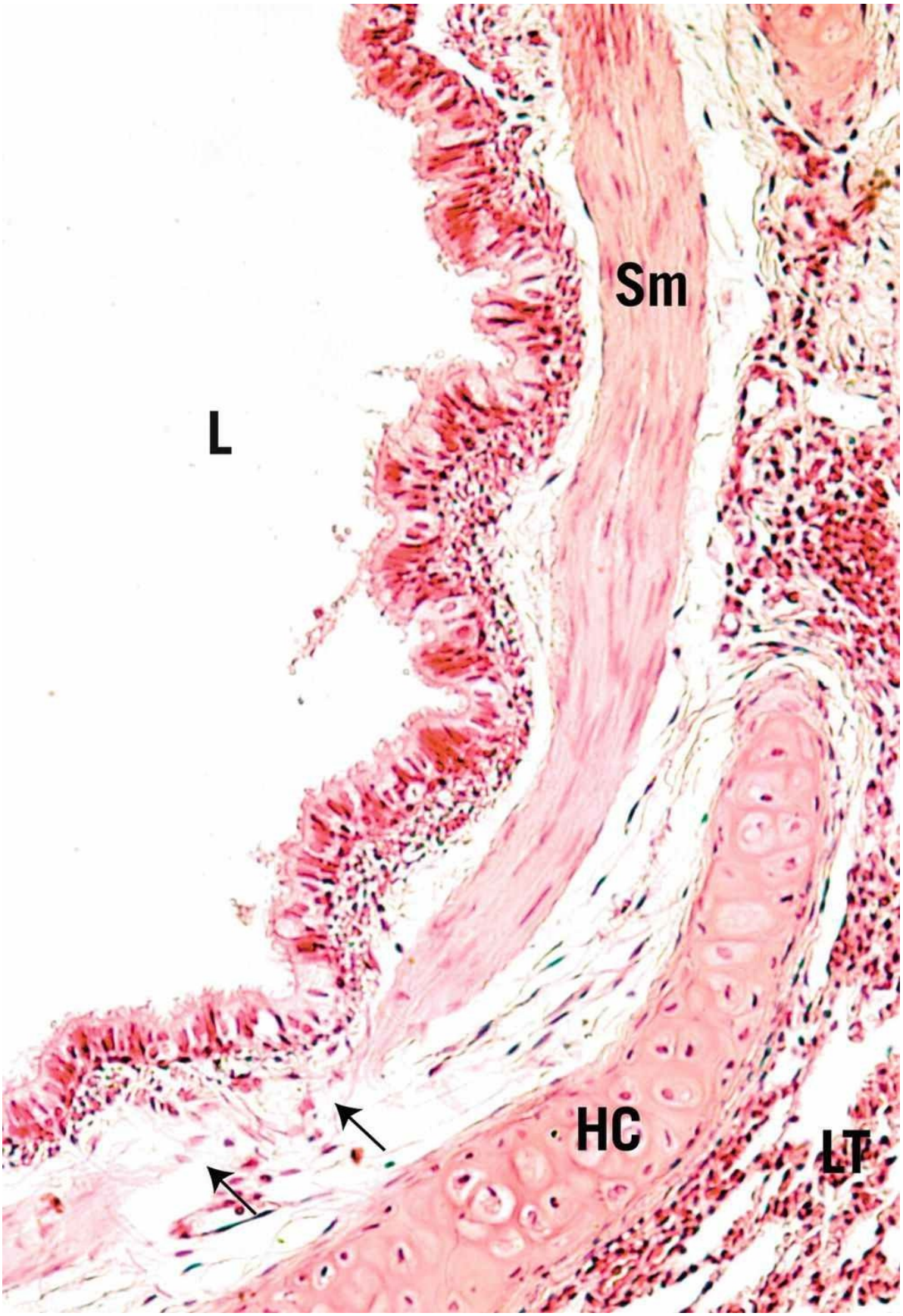
Sm
L
HC
LT

FIGURE 2

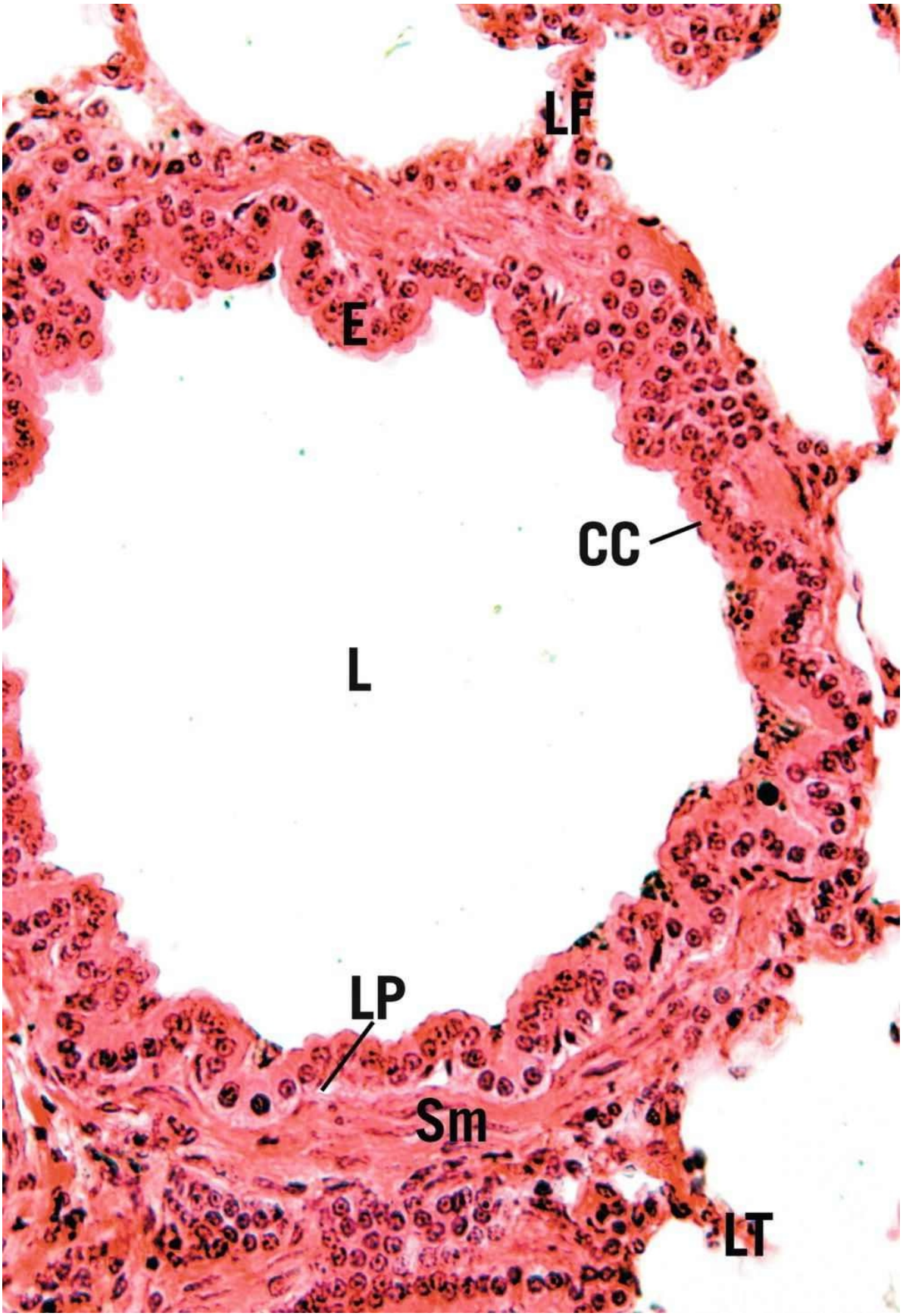
LF
E
CC
L
LP
Sm
LT

FIGURE 3

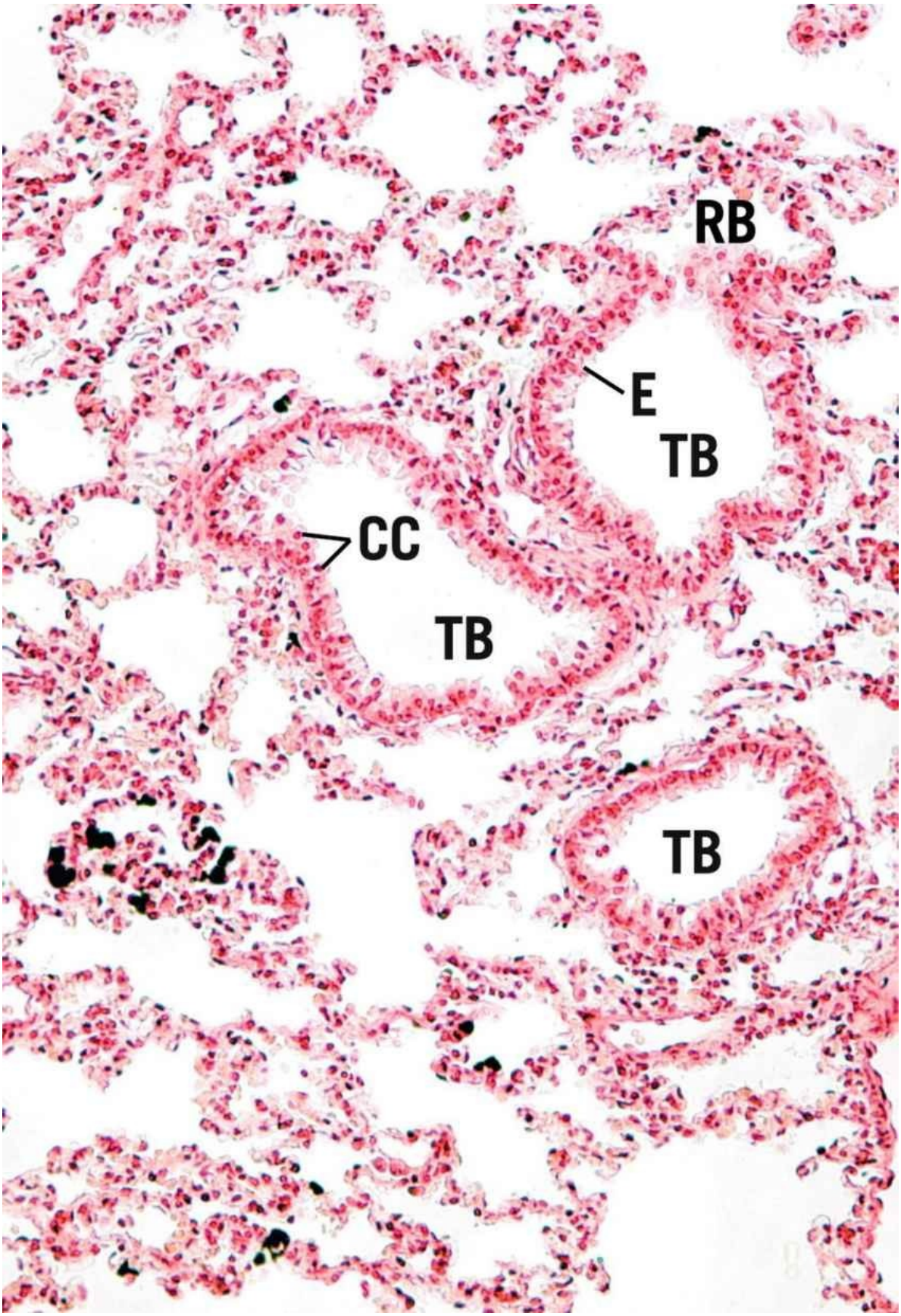
RB
E
TB
CC
TB
TB

FIGURE 4

PLATE 12-5 Lung Tissue

FIGURE 1 Respiratory bronchiole. Paraffin section. ×270.

The respiratory bronchiole whose lumen (L) occupies the lower half of this photomicrograph presents an apparently thick wall with small outpocketings of **alveoli** (A). It is in these alveoli that gaseous exchanges first occur. The wall of the respiratory bronchiole is composed of a simple cuboidal epithelium consisting of some ciliated cells and **club cells** (CC). The remainder of the wall presents an incomplete layer of smooth muscle cells surrounded by fibroelastic connective tissue. Careful examination of this photomicrograph reveals that the wall of the respiratory bronchiole is folded upon itself, thus giving a misleading appearance of thick walls.

FIGURE 2 Alveolar duct. l.s. Human. Paraffin section. ×132.

Alveolar ducts (AD), unlike respiratory bronchioles, do not possess a wall of their own. These structures are lined by a simple squamous **epithelium** (E), composed of highly attenuated cells. Alveolar ducts present numerous outpocketings of **alveoli** (A), and they end in **alveolar sacs** (AS), consisting of groups of alveoli clustered around a common airspace. Individual alveoli possess small smooth muscle cells that, acting like a purse string, control the opening into the alveolus. These appear as small knobs (*arrow*). A region similar to the *boxed area* is presented at a higher magnification in Figure 3.

FIGURE 3 Interalveolar septum. Monkey. Plastic section. ×540.

This photomicrograph is a higher magnification of a region similar to the *boxed area* of Figure 2. Two alveoli (A) are presented, recognizable as empty spaces separated from each other by an **interalveolar septum** (IS). The septum is composed of a **capillary** (Ca), the nucleus (*asterisk*) of whose endothelial lining

bulges into the lumen containing **red blood cells** (RBC). The interalveolar septum as well as the entire alveolus is lined by **type I pneumocytes** (P1), which are highly attenuated squamous epithelial cells, interspersed with **type II pneumocytes** (P2). Thicker interalveolar septa house **blood vessels** (BV) and connective tissue elements including macrophages known as **dust cells** (DC). Note the presence of **smooth muscle cells** (Sm) and connective tissue elements that appear as knobs at the entrance into the alveolus.

FIGURE 4 Lung. Dust cells. Paraffin section. ×270.

The highly vascular nature of the lung is evident in this photomicrograph, since the blood vessels (BV) and the **capillaries** (Ca) of the interalveolar septa are filled with red blood cells. The dark blotches that appear to be scattered throughout the lung tissue represent **dust cells** (DC), macrophages that have phagocytosed particulate matter. *Inset*. **Lung. Dust cell. Monkey. Plastic section.** ×540. The **nucleus** (N) of a **dust cell** (DC) is surrounded by phagosomes containing particulate matter that was probably phagocytosed from an alveolus of the lung.

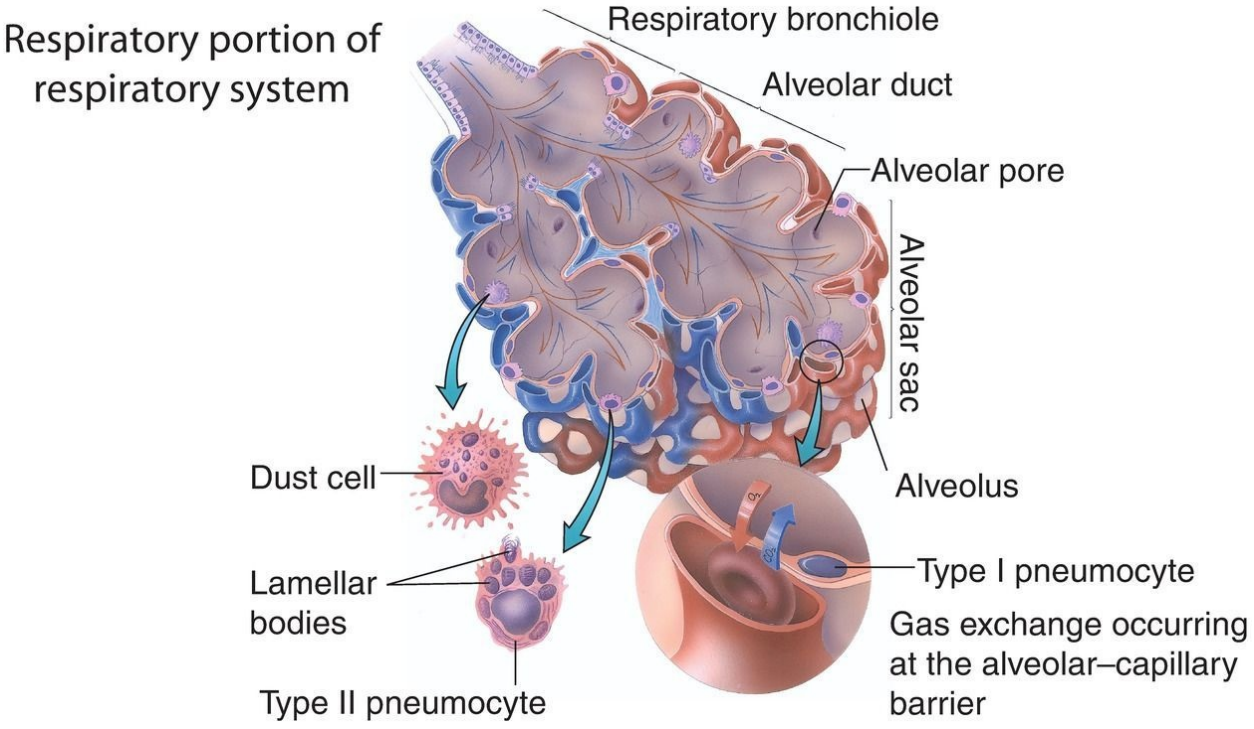

KEY

A	alveolus	**CC**	club cell	**N**	nucleus
AD	alveolar duct	**DC**	dust cell	**P1**	type I pneumocytes
AS	alveolar sac	**E**	epithelium	**P2**	type II pneumocytes
BV	blood vessel	**IS**	interalveolar septum	**RBC**	red blood cells
Ca	capillary	**L**	lumen	**Sm**	smooth muscle

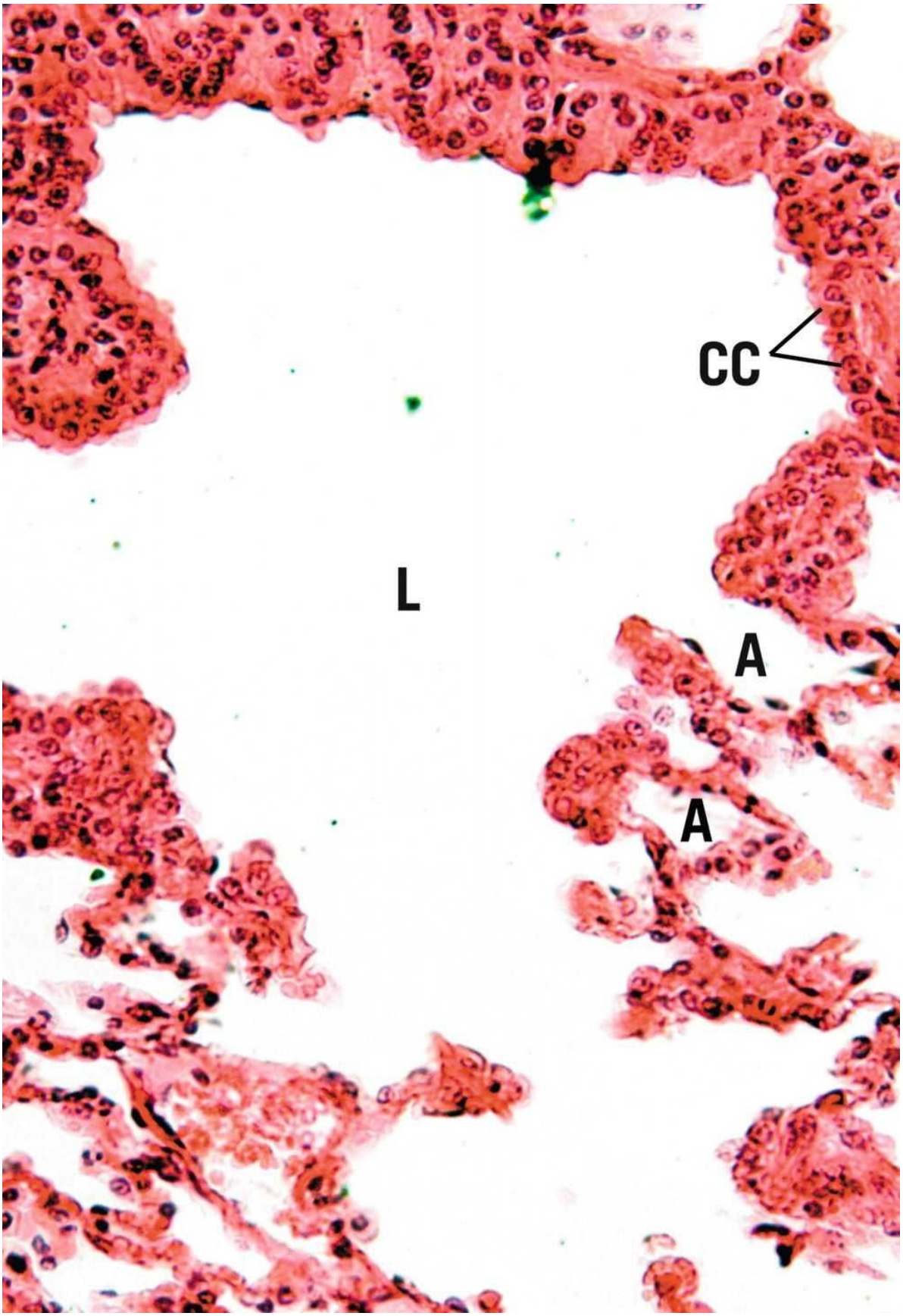
CC
L
A
A

FIGURE 1

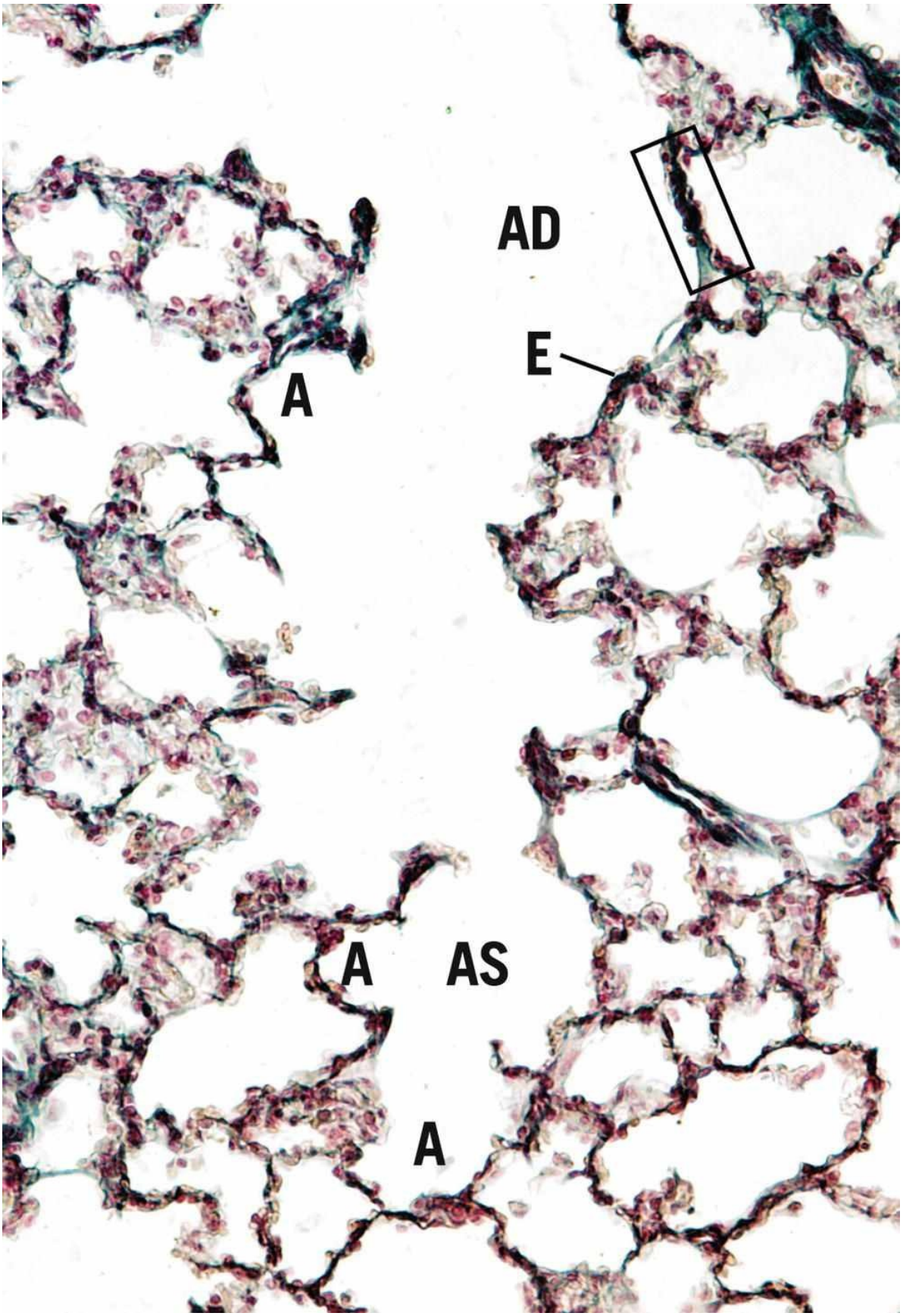
AD
E
A
A
AS
A

FIGURE 2

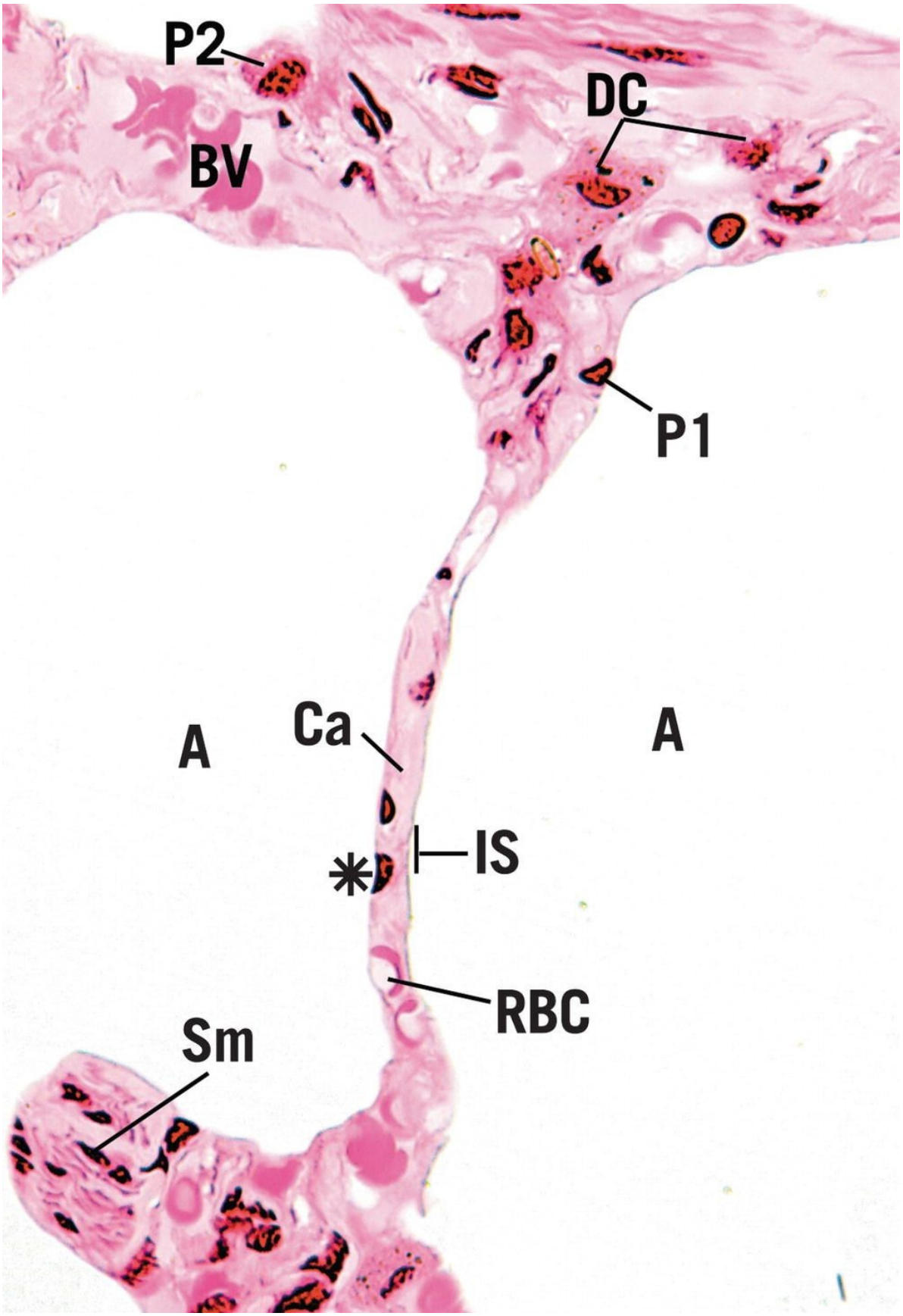
P2
DC
BV
P1
A
Ca
A
IS
RBC
Sm

FIGURE 3

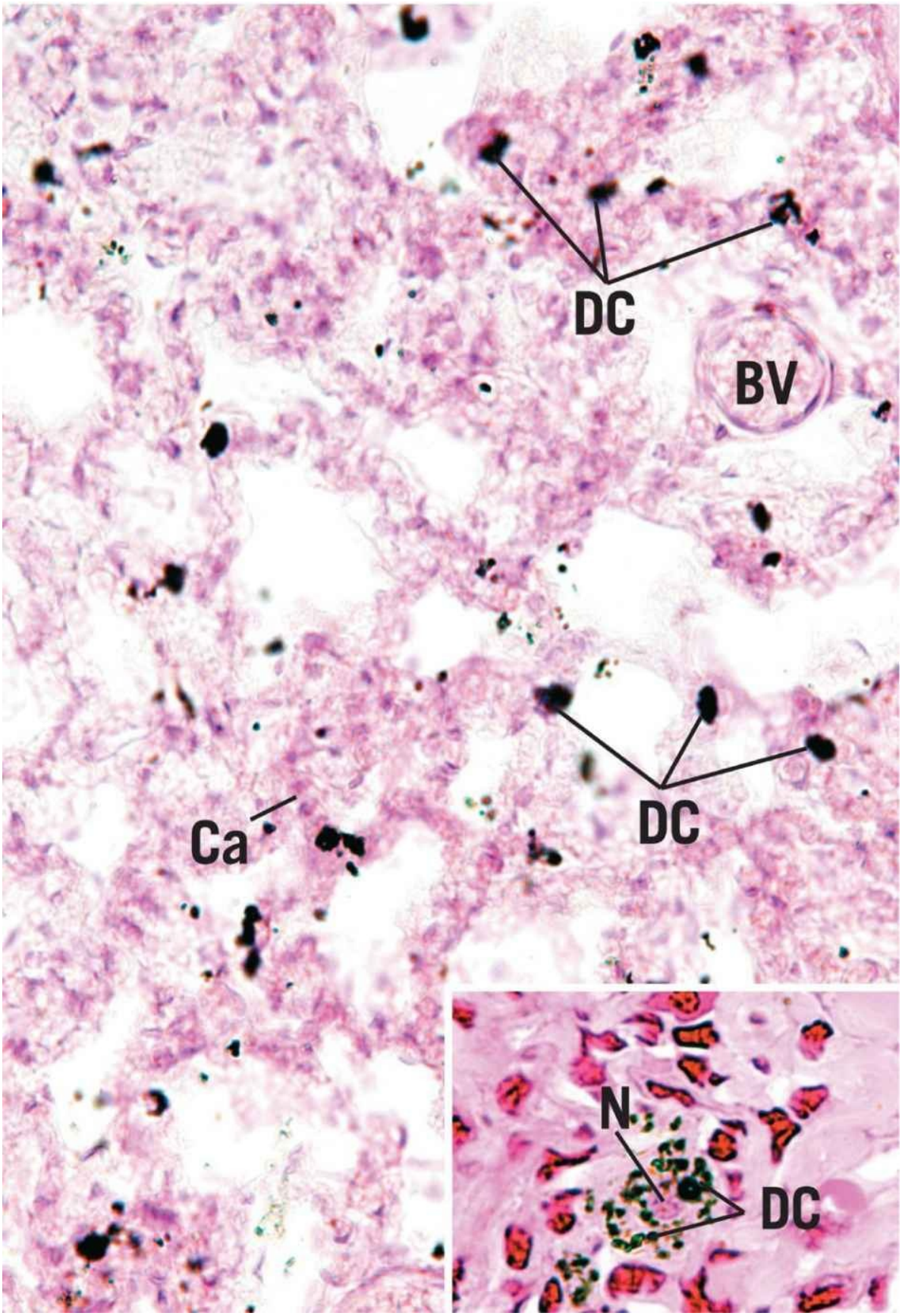
DC
BV
DC
Ca
N
DC

FIGURE 4

PLATE 12-6 Blood–Air Barrier, Electron Microscopy

FIGURE 1 Blood–air barrier. Dog. Electron microscopy. ×85,500.

The blood–air barrier is composed of highly attenuated **endothelial cells** (EC), **type I pneumocytes** (P1), and an intervening **basal lamina** (BL). Note that the cytoplasm (*arrows*) of both cell types is greatly reduced, as evidenced by the close proximity of the plasmalemma on either side of the cytoplasm. The airspace of the **alveolus** (A) is empty, whereas the capillary **lumen** (L) presents a part of a **red blood cell** (RBC). (From DeFouw D. Vesicle numerical densities and cellular attenuation: comparisons between endothelium and epithelium of the alveolar septa in normal dog lungs. Anat Rec 1984;209:77–84.)

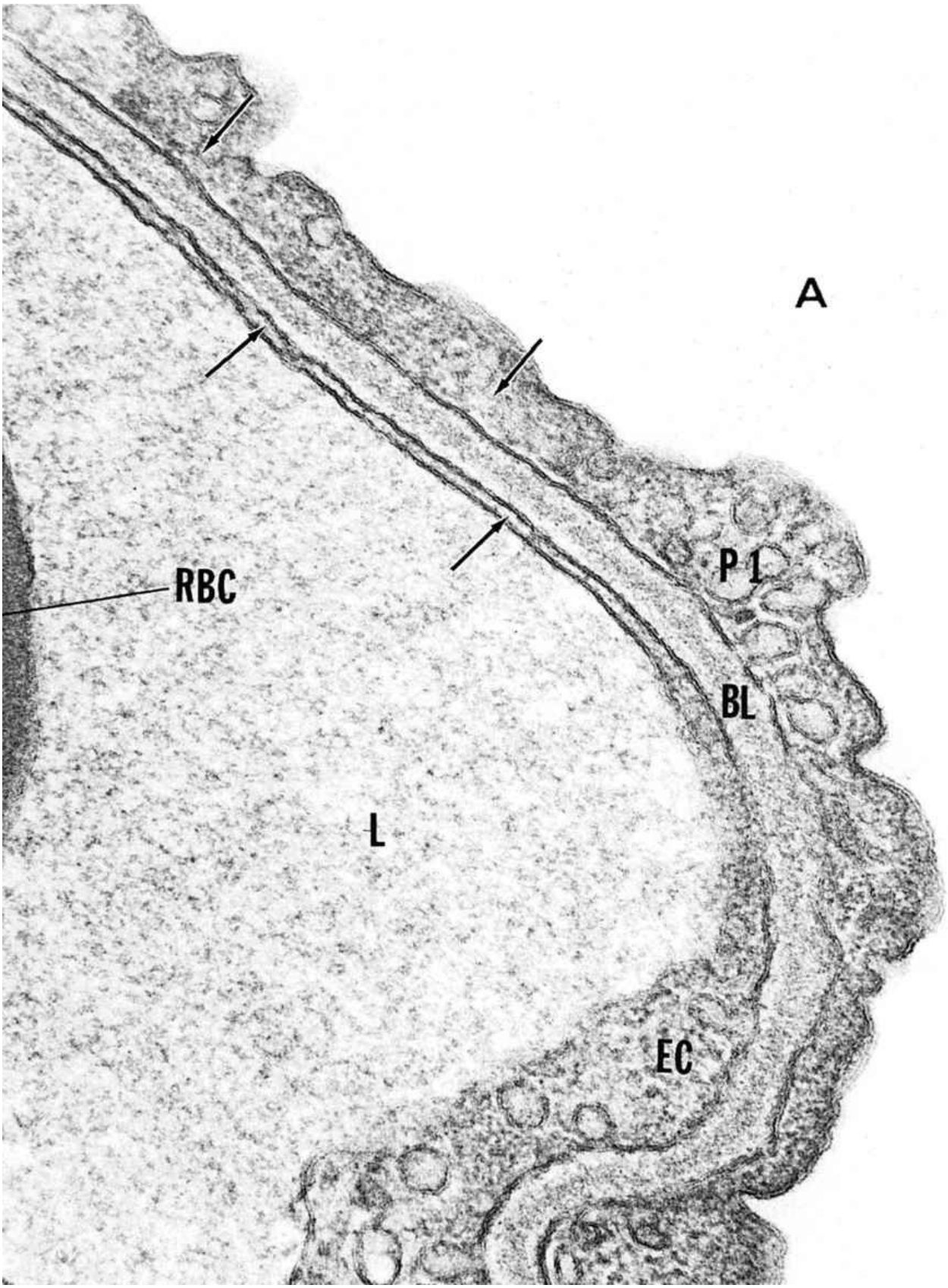
A
RBC
P 1
BL
L
EC

Selected Review of Histologic Images

REVIEW PLATE 12-1

FIGURE 1 Trachea. Monkey l.s. Paraffin section. ×132.

The trachea is lined by a pseudostratified ciliated columnar **epithelium** (Ep) with goblet cells that secrete mucinogen. When mucinogen becomes hydrated, it is known as mucin, and when it is mixed with material in the tracheal **lumen** (L), it becomes known as mucus. The lamina propria is relatively thin, whereas the submucosa is thick and contains **mucous** and **seromucous glands** (GI), whose secretory product is delivered to the epithelial surface via ducts that pierce the lamina propria. The **perichondrium** (Pc) of the hyaline **cartilage C-rings** (C-ring) merges with the submucosal connective tissue. Note the rich **vascular supply** (BV).

FIGURE 2 Trachea. Monkey l.s. Paraffin section. ×270.

This photomicrograph is a higher magnification of a region of Figure 1. The pseudostratified, ciliated columnar **epithelium** (Ep) lining the **lumen** (L) is separated from the underlying **glandular** (Gl) **lamina propria** (LP) by the basement membrane. The submucosa and the lamina propria both have a rich **vascular supply** (BV). The **C-ring** (C-ring), with its attendant **perichondrium** (Pc), constitutes the most substantive layer of the tracheal wall. Note that there is no smooth muscle between the C-ring and the epithelium.

FIGURE 3 Trachea. Monkey l.s. Paraffin section. ×540.

This photomicrograph is a higher magnification of a region of Figure 2. The **cilia** (*arrowheads*) of this pseudostratified, ciliated columnar epithelium are clearly evident as they project into the **lumen** (L). Three of the cell types composing this epithelium may easily be recognized, the short **basal cells** (Bc), the large **goblet cells** (Gc) with their expanded theca, and the narrow, tall **ciliated cells** (Cc). Observe the **terminal bars** (*white arrow*) at the apical regions of the tall cells. The **lamina propria** (LP) is separated from the epithelium by the basement membrane.

FIGURE 4 Intrapulmonary bronchus. Monkey x.s. Paraffin section. ×132.

Intrapulmonary bronchi are relatively large conduits for air, whose **lumina** (L) are lined by a typical respiratory **epithelium** (*arrows*). Smooth muscle is located at the junction of the **lamina propria** (LP) and the submucosa. **Seromucous glands** (Gl) are present in the submucosa. Plates of **hyaline cartilage** (CP) act as the skeletal support, maintaining the patency of the bronchus. The entire structure is surrounded by lung tissue.

KEY

Bc	basal cell	**C-ring**	cartilage C-ring	**CP**	hyaline cartilage
BV	vascular supply (blood vessel)	**Ep**	epithelium	**L**	lumen
		Gc	goblet cell	**LP**	lamina propria
Cc	ciliated cell	**Gl**	gland	**Pc**	perichondrium

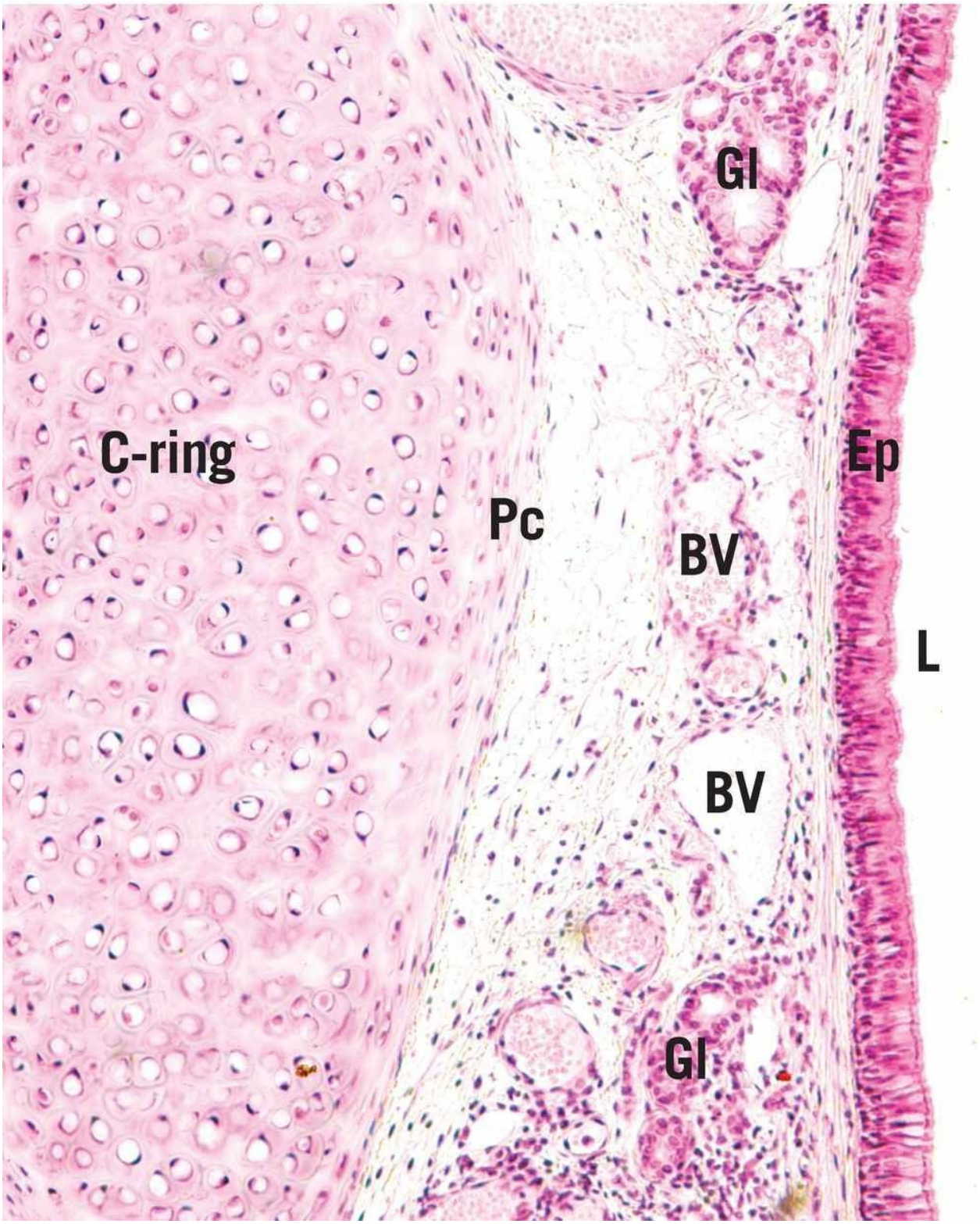

FIGURE 1

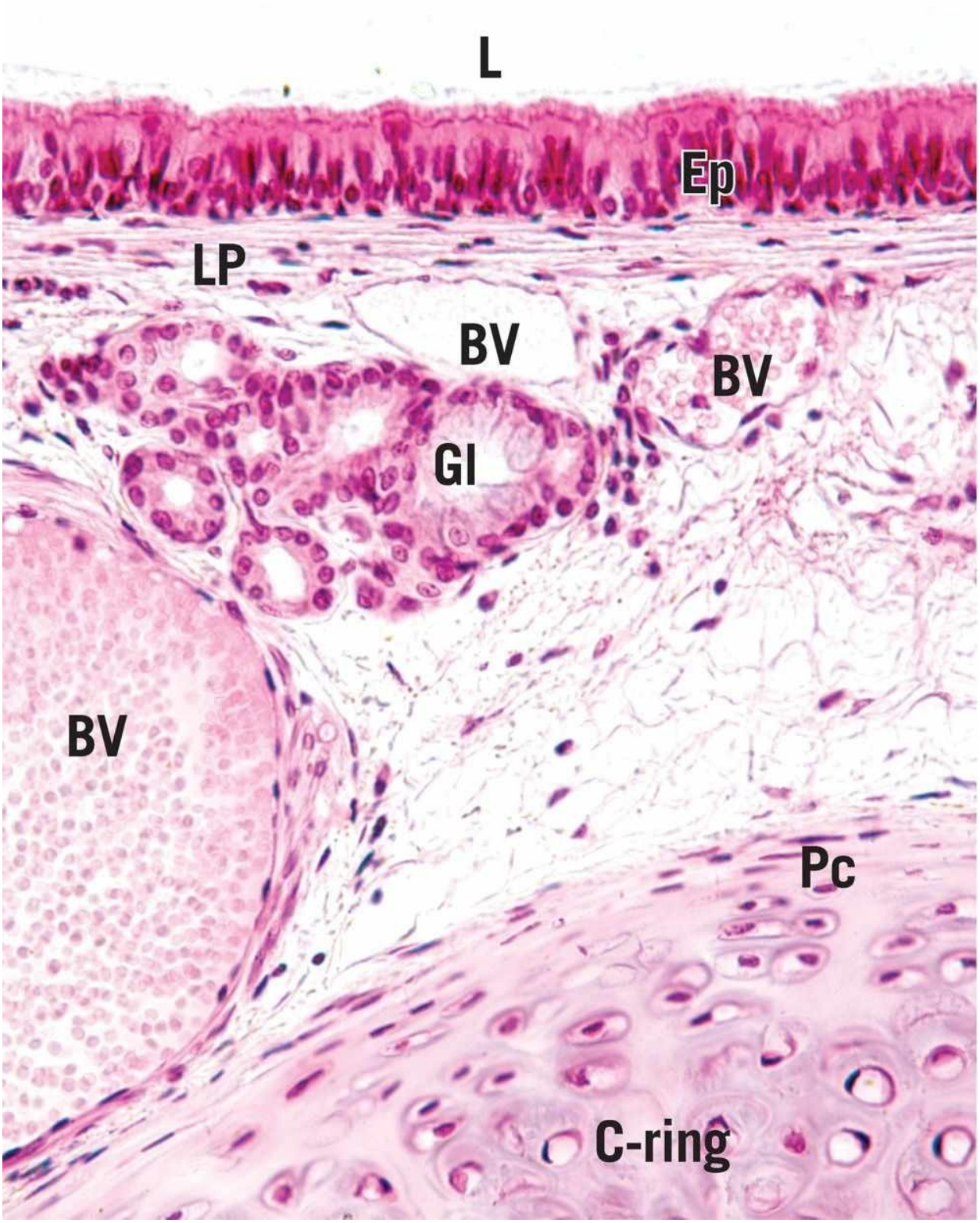

FIGURE 2

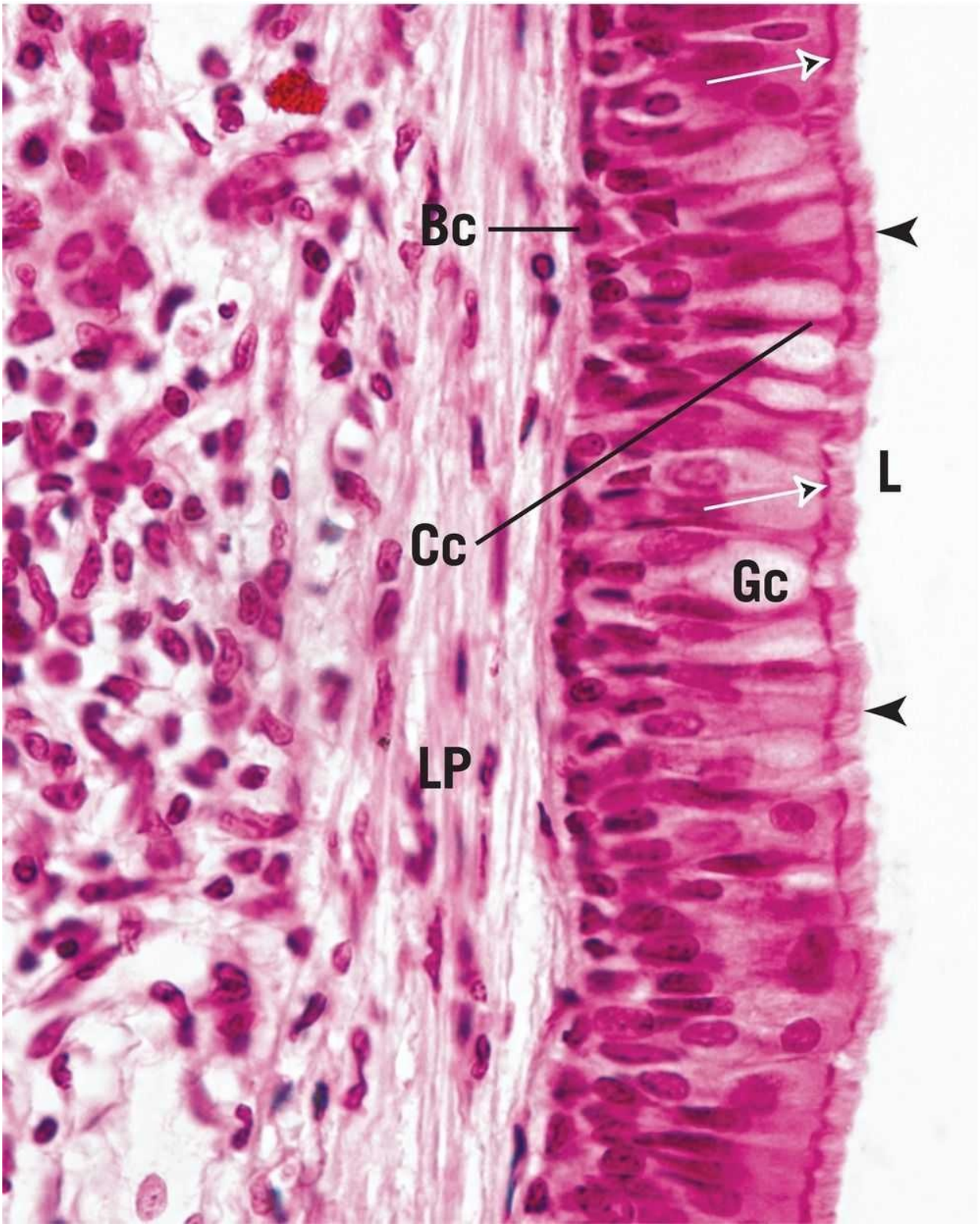

FIGURE 3

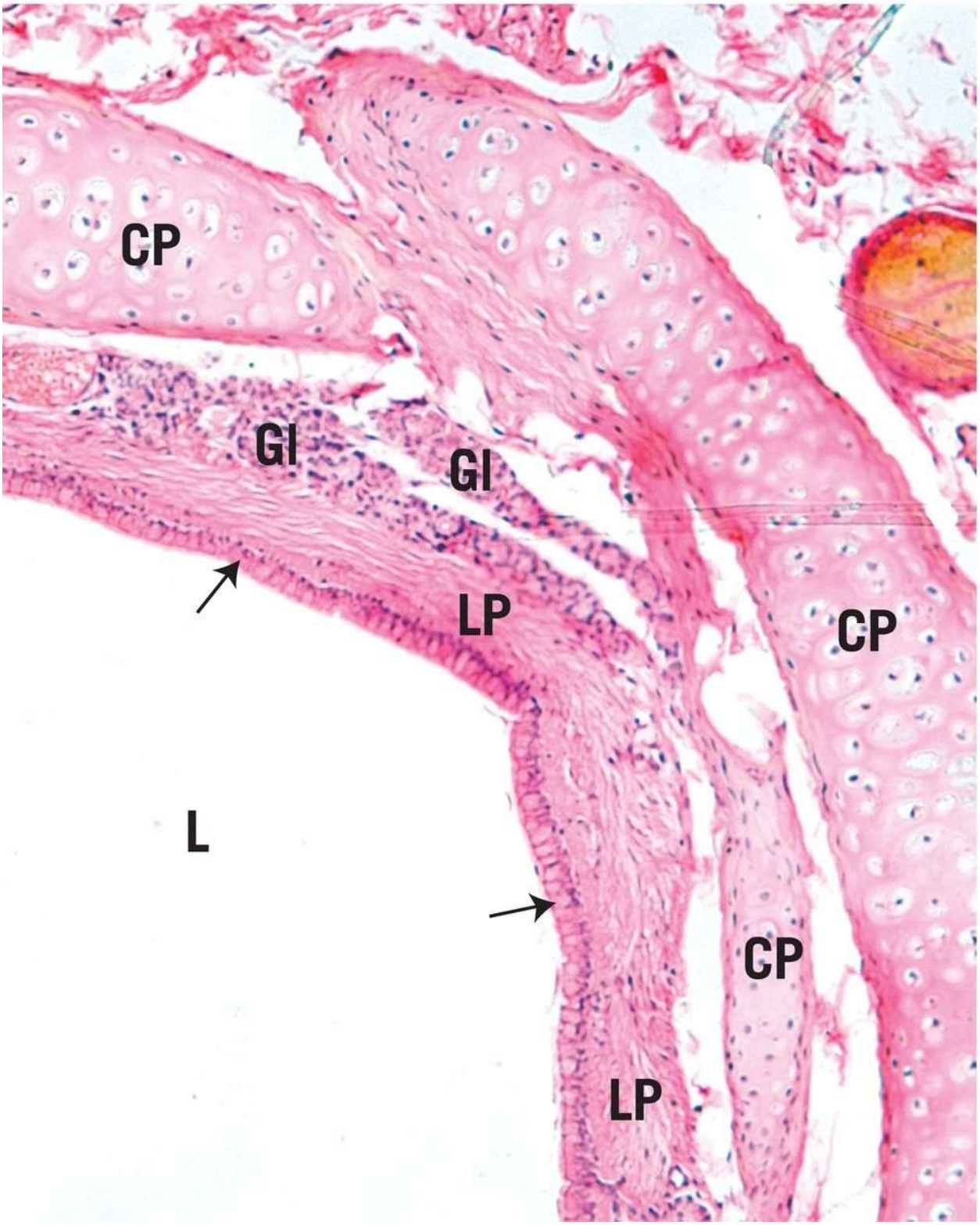

FIGURE 4

REVIEW PLATE 12-2

FIGURE 1 Bronchiole. Opossum x.s. Paraffin section. ×132.

Bronchioles maintain their patent **lumen** (L) by the elastic fibers radiating from their circumference. The lumina of bronchioles are lined by simple columnar to simple cuboidal **epithelium** (Ep), interspersed with club cells, depending on the diameter of the bronchiole. The lamina propria is thin and is surrounded by **smooth muscle** (*arrow*), which encircles the lumen. Bronchioles have no glands in their walls and are surrounded by **lung tissue** (A) and are accompanied by a well-developed blood supply, as evidenced by the **small arterioles** (sA).

FIGURE 2 Respiratory bronchiole. Monkey l.s. Paraffin section. ×270.

The first regions of the bronchial tree where exchange of gases may occur are the **respiratory bronchioles** (L-RB). These have very small diameters, and their lumina are lined with a simple cuboidal epithelium interspersed with **club cells** (*arrows*) and occasional **alveoli** (A) open from their walls. Respiratory bronchioles end in an atrium from which **alveolar ducts** (L-AD) emanate. Note the lumen of a **capillary** (*arrowhead*) housing erythrocytes.

KEY

A	lung tissue (alveoli)	**L**	lumen	**L-RB**	respiratory bronchiole
Ep	epithelium	**L-AD**	alveolar duct	**sA**	small arteriole

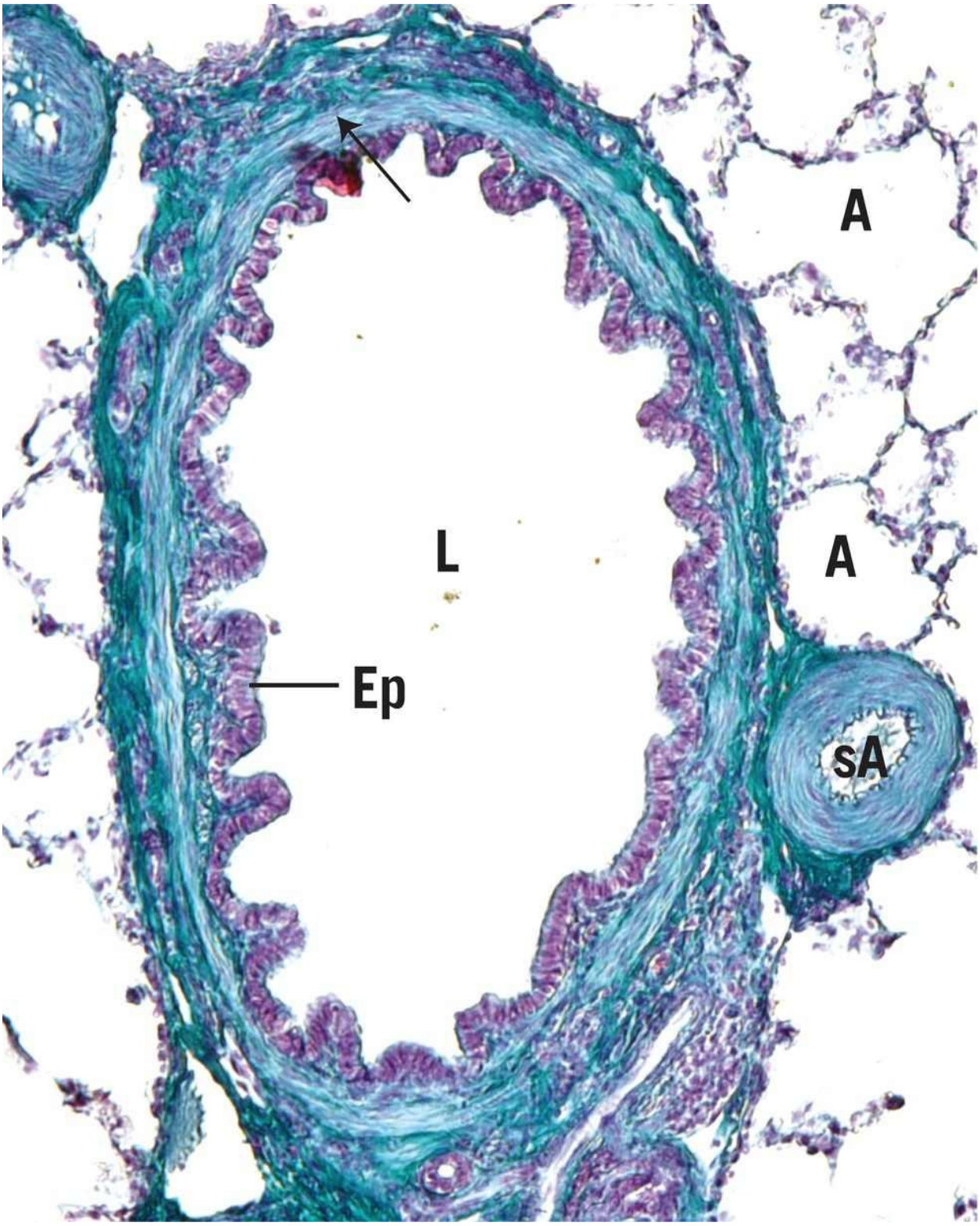

FIGURE 1

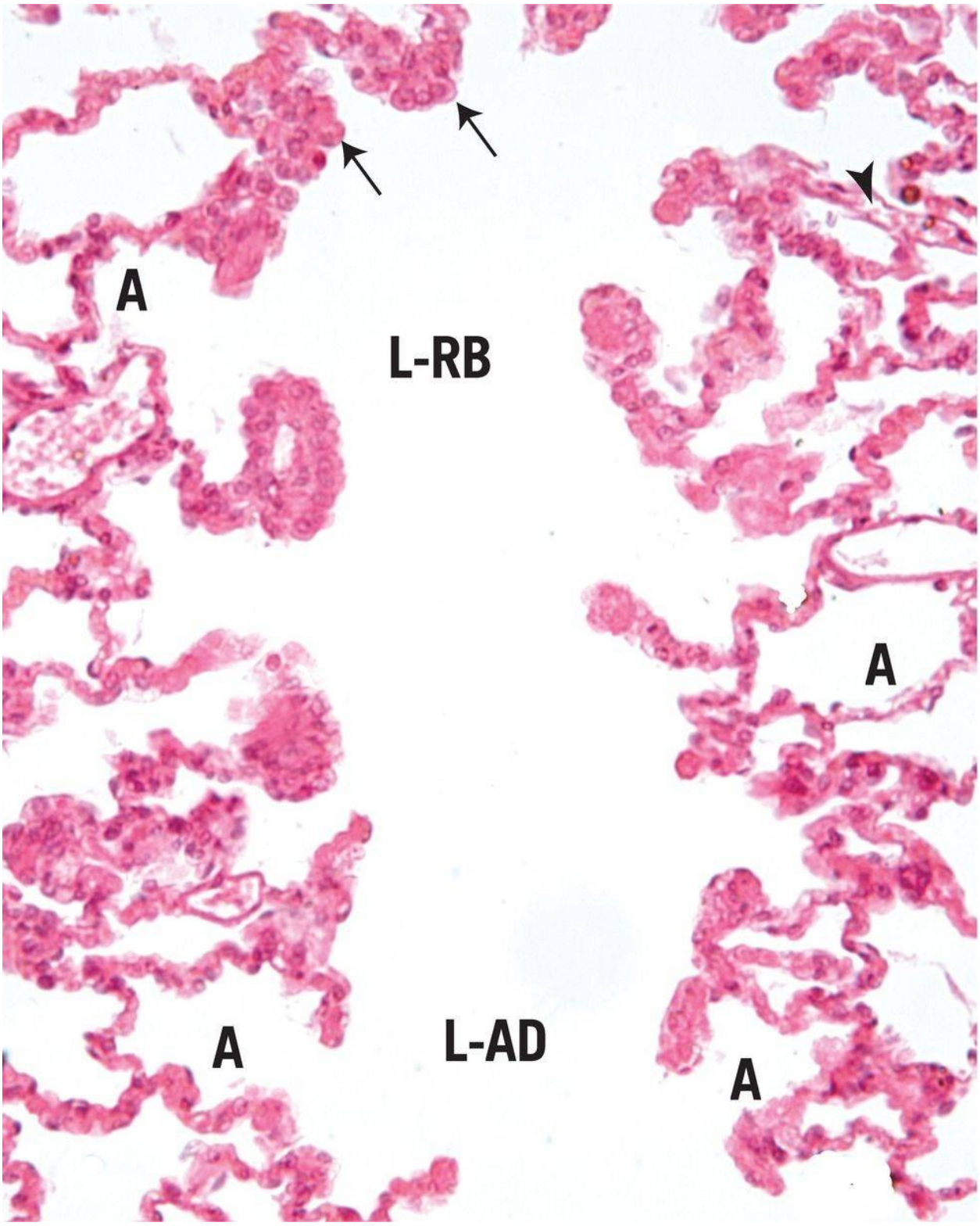

FIGURE 2

Summary of Histological Organization

I. CONDUCTING PORTION

A. Nasal Cavity

1. Respiratory Region

The **respiratory region** is lined by **respiratory** (**pseudostratified ciliated columnar**) **epithelium**. The subepithelial connective tissue is richly vascularized and possesses seromucous glands.

2. Olfactory Region

The epithelium of the **olfactory region** is thick, **pseudostratified ciliated columnar epithelium** composed of three cell types: **basal cell**, **sustentacular cells**, and **olfactory cells**. The lamina propria is richly vascularized and possesses **Bowman's glands**, which produce a watery secretion.

B. Larynx

The **larynx** is lined by a **respiratory epithelium** except for certain regions that are lined by **stratified squamous nonkeratinized epithelium**. From superior to inferior, the **lumen** of the larynx presents three regions: the **vestibule**, **the ventricle,** and the **infraglottic cavity**. The **ventricular** and **vocal folds** are the superior and inferior boundaries of the ventricle, respectively. Cartilages, extrinsic and intrinsic muscles, as well as mucous and seromucous glands are present in the larynx.

C. Trachea

1. Mucosa

The **mucosa** of the trachea is composed of a **respiratory epithelium** with numerous **goblet cells**, a **lamina propria**, and a well-defined **elastic lamina**.

2. Submucosa

The **submucosa** houses **mucous** and **seromucous glands**.

3. Adventitia

The **adventitia** is the thickest portion of the tracheal wall. It houses the **C-rings** of **hyaline cartilage** (or thick connective tissue between the rings). Posteriorly, the **trachealis muscle** (smooth muscle) fills in the gap between the free ends of the cartilage.

D. Extrapulmonary Bronchi

Extrapulmonary bronchi resemble the trachea in histologic structure.

E. Intrapulmonary Bronchi

These and subsequent passageways are completely surrounded by lung tissue.

1. Mucosa

Intrapulmonary bronchi are lined by **respiratory epithelium** with **goblet cells**. The subepithelial connective tissue is no longer bordered by an elastic lamina.

2. Muscle

Two ribbons of **smooth muscle** are wound helically around the mucosa.

3. Cartilage

The C-rings are replaced by irregularly shaped **hyaline cartilage plates** that encircle the smooth muscle layer. **Dense collagenous connective tissue** connects the perichondria of the cartilage plates.

4. Glands

Seromucous glands occupy the connective tissue between the cartilage plates and smooth muscle. **Lymphatic nodules** and branches of the pulmonary arteries are also present.

F. Bronchioles

Bronchioles are lined by **ciliated simple columnar** to **simple cuboidal epithelium** interspersed with nonciliated **club cells (Clara cells)**. **Goblet cells**

are found only in larger bronchioles. The **lamina propria** possesses no glands and is surrounded by **smooth muscle**. The walls of bronchioles are not supported by cartilage. The largest bronchioles are about 1 mm in diameter.

G. Terminal Bronchioles

Terminal bronchioles are usually less than 0.5 mm in diameter. The lumen is lined by **simple cuboidal epithelium** (some ciliated) interspersed with **club cells (Clara cells)**. The connective tissue and smooth muscle of the wall of the terminal bronchioles are greatly reduced.

II. RESPIRATORY PORTION

A. Respiratory Bronchiole

Respiratory bronchioles resemble terminal bronchioles, but they possess outpocketings of **alveoli** in their walls. This is the first region where exchange of gases occurs.

B. Alveolar Ducts

Alveolar ducts possess no walls of their own. They are long, straight tubes lined by **simple squamous epithelium** and display numerous outpocketings of **alveoli**. Alveolar ducts end in alveolar sacs.

C. Alveolar Sacs

Alveolar sacs are composed of groups of **alveoli** clustered around a common airspace.

D. Alveolus

An **alveolus** is a small airspace partially surrounded by highly attenuated epithelium. Two types of cells are present in the lining: **type I pneumocytes** (lining cells) and **type II pneumocytes** (produce surfactant). The opening of the alveolus is controlled by **elastic fibers**. Alveoli are separated from each other by richly vascularized walls known as **interalveolar septa**, some of which present **alveolar pores** (communicating spaces between alveoli). **Dust cells**

(macrophages), **fibroblasts**, and other **connective tissue elements** may be noted in interalveolar septa. The **blood–air barrier** is a part of the interalveolar septum, the thinnest of which is composed of surfactant, **continuous endothelial cells**, **type I pneumocyte**, and their intervening **fused basal laminae**.

CHAPTER 13

DIGESTIVE SYSTEM I

CHAPTER OUTLINE

GRAPHICS

Graphic 13-1 Tooth and Tooth Development p. 360
Graphic 13-2 Tongue and Taste Bud p. 361

TABLES

Table 13-1 Summary of the Oral Mucosa p. 352

PLATES

Plate 13-1 Lip p. 362
Figure 1 Lip. Human
Figure 2 Lip. Human. Internal aspect
Figure 3 Lip. Human. External aspect
Figure 4 Lip. Human. Vermillion zone
Plate 13-2 Tooth and Pulp p. 364
Figure 1 Tooth. Human. Ground section
Figure 2 Tooth. Human. Ground section
Figure 3 Pulp. Human
Figure 4 Pulp. Human
Plate 3-3 Periodontal Ligament and Gingiva p. 366
Figure 1 Periodontal ligament. Human
Figure 2 Periodontal ligament. Human
Figure 3 Gingiva. Human
Figure 4 Gingiva. Human
Plate 13-4 Tooth Development p. 368
Figure 1a Tooth Development. Dental lamina. Frontal section
Figure 1b Tooth Development. Bud stage. Frontal section
Figure 2 Tooth Development. Cap stage. Frontal section
Figure 3 Tooth Development. Bell stage. Frontal section
Figure 4 Tooth Development. Apposition. Frontal section
Plate 13-5 Tongue p. 370
Figure 1 Tongue. Human ls
Figure 2 Tongue Human ls
Figure 3 Circumvallate papilla x.s.
Plate 13-6 Tongue and Palate p. 372
Figure 1 Circumvallate papilla
Figure 2 Taste bud
Figure 3 Hard palate. Human
Figure 4 Soft palate. Human
Plate 13-7 Teeth and Nasal Aspect of the Hard Palate p. 374
Figure 1 Human central incisor roots
Figure 2 Hard palate. Human
Figure 3 Hard palate. Human
Plate 13-8 Teeth Scanning Electron Micrograph of Enamel p. 376
Figure 1 Human enamel. Scanning electron microscopy.
Plate 13-9 Teeth Scanning Electron Micrograph of Dentin p. 377
Figure 1 Human dentin. Scanning electron microscopy.
Review Plate 13-1 p. 378
Figure 1 Lip. l.s. Human. Paraffin section
Figure 2 Tongue tip. l.s. Human. Paraffin section
Figure 3 Tongue tip. l.s. Human. Paraffin section
Figure 4 Tongue tip. l.s. Human. Paraffin section
Review Plate 13-2 p. 380
Figure 1 Adjoining first and second molar teeth. l.s. Human. Paraffin section
Figure 2 Incisor tooth. l.s. Human. Paraffin section

The digestive system functions in the ingestion, digestion, and absorption of food as well as in the elimination of its unusable portions. To accomplish these functions, the digestive system is organized into three major components:

1. the oral cavity, where food is reduced in size, is moistened, begins to be digested, and is introduced as small spherical portions, each known as a **bolus**, into the alimentary canal;
2. a muscular alimentary canal, along whose lumen the ingested foods are converted, both physically and chemically, into absorbable substances; and
3. a glandular portion, which provides fluids, enzymes, and emulsifying agents necessary so that the alimentary canal can perform its various functions.

Oral Region: Oral Cavity

The **oral cavity** may be subdivided into two smaller cavities: the externally positioned vestibule and the internally placed oral cavity proper.

- The **vestibule** is the space bounded by the lips and cheeks anteriorly and laterally, whereas its internal boundary is formed by the dental arches. The ducts of the parotid glands deliver their secretory products into the vestibule.
- The **oral cavity proper** is bounded by the teeth externally, the floor of the mouth inferiorly, and the hard and soft palates superiorly (Graphics 13-1 and 13-2).
    - At its posterior extent, the oral cavity proper is separated from the oral pharynx by an imaginary plane drawn between the palatoglossal folds just anterior to the palatine tonsils.

Both the oral cavity proper and the vestibule are lined by **stratified squamous epithelium**, which in regions that are subject to abrasive forces is modified into **stratified squamous keratinized** (or **parakeratinized**) **epithelium** (see Table 13-1).

Table 13-1 Summary of the Oral Mucosa

Mucosal Region	Type of Epithelium	Height of Connective Tissue Papillae	Special Comments
Lip			
Skin aspect	Stratified squamous keratinized	Medium	Hair, sebaceous glands, and sweat glands
Vermillion zone	Stratified squamous keratinized	High	Few sebaceous glands? The vermilion zone must be moistened by tongue
Vestibular aspect	Lining mucosa	Medium	Mucous (mixed?) salivary glands
Cheek			
Skin aspect	Stratified squamous keratinized	Medium	Hair, sebaceous glands, and sweat glands
Vestibular aspect	Lining mucosa	Medium	Mucous (mixed?) salivary glands; Fordyce's granules
Gingiva			
Free and attached	Masticatory mucosa	High	Tightly bound to periosteum
Sulcular	Lining mucosa	Low	
Junctional epithelium	Lining mucosa	None	Attached to tooth surface by hemidesmosomes
Col	Lining mucosa (junctional epithelium?)	Low to none	
Alveolar Mucosa			
	Lining mucosa	Low	Some minor salivary glands
Hard Palate			
Anterior lateral	Masticatory mucosa	High	Fat globules
Posterior lateral	Masticatory mucosa	High	Mucous salivary glands
Raphe	Masticatory mucosa	High	Tightly bound to periosteum
Soft Palate			
	Lining mucosa	Low	Elastic lamina; mucous salivary glands
Uvula	Lining mucosa	Low	Mucous salivary glands
Floor of Mouth			
	Lining mucosa	Low	Mucous salivary glands
Tongue			
Dorsal surface	Specialized mucosa		Taste buds; lingual papillae, serous, mucous, and mixed salivary glands; lingual tonsils
Ventral surface	Lining mucosa	Low	Plica fimbriata

Reprinted from Leslie P. Gartner. Essentials of Oral Histology and Embryology, 3rd ed. Baltimore: Jen House Publishing Company, 1999. p. 118, with permission.

Oral Mucosa

The epithelium and underlining connective tissue constitute the **oral mucosa**. If the epithelium is keratinized (or parakeratinized), the mucosa is said to be **masticatory mucosa**, and if the epithelium is not keratinized, the mucosa is

referred to as **lining mucosa**. It should be noted that most of the oral cavity possesses lining mucosa, with the exception of the gingiva, hard palate, and the dorsal surface of the tongue that are covered by masticatory mucosa.

Additionally, the oral cavity has areas of specialized epithelia where intraepithelial structures, known as **taste buds**, function in taste perception. Most taste buds are located on the dorsal surface of the tongue, although the palate and pharynx also possess a few of these structures. Mucosa, whose epithelium contains taste buds, is known as **specialized mucosa**. Each taste bud recognizes one or more of the five taste sensations: sour, sweet, salt, umami (savory), or bitter. In some individuals, taste buds can also recognize fat as a taste.

The contents of the oral cavity are the teeth, utilized in biting and mastication, and the tongue, a muscular structure that functions in the preparation of the bolus, tasting of the food, and beginning of deglutition (swallowing), among others.

Salivary Glands, Palate, and Tonsils

The three pairs of major salivary glands, parotid, sublingual, and submandibular deliver their secretions into the oral cavity. The hard palate assists the tongue in the preparation of the bolus, and the soft palate, a moveable structure, seals the communication between the oral and nasal pharynges, thus preventing passage of food and fluids from the former into the latter.

- The connective tissue underlying the epithelium of the oral cavity is richly endowed with **minor salivary glands** that, secreting **saliva** in a continuous fashion, contribute to the maintenance of a moist environment.
    - Saliva functions also in assisting in the process of deglutition by acting as a lubricant for dry foods and for holding the bolus together in a semisolid mass.
    - Moreover, enzymes present in saliva initiate digestion of carbohydrates, while **secretory antibodies** (**IgA**) protect the body against antigenic substances. Additionally, antibacterial agents, **lysozymes** and **lactoferrin**, are also secreted by the major salivary glands.

The entrance to the pharynx is guarded against bacterial invasion by the **tonsillar ring**, composed of the **lingual**, **pharyngeal**, and **palatine tonsils.**

Teeth, Odontogenesis, and Tongue

The contents of the oral cavity are the **teeth**, utilized in biting and mastication of food and the **tongue**, a muscular structure that functions in the preparation of the bolus, tasting of the food, and beginning of deglutition (swallowing).

Teeth

Humans have two sets of dentition; there are 20 **deciduous teeth** in the mouth of a child, and as they are exfoliated, they are replaced by the **permanent dentition**, composed of 20 **succedaneous teeth** and an additional 12 **accessional teeth** for a total of 32 permanent teeth. At approximately 6 to 13 years of age, the dentition is mixed in that both deciduous and permanent teeth are present in the mouth at the same time. The increase in the number of teeth is probably a function of the greater space availability in the adult mouth. Each tooth is composed of a **crown**, **root**, and the **cervix**, where the crown and root contact each other (see Graphic 13-1). Three calcified substances, **enamel**, **dentin**, and **cementum**, form the substance of each tooth. Dentin is located both in the crown (**coronal dentin**) and in the root (**radicular dentin**) and surrounds the **pulp**, a highly vascularized and ordered connective tissue. Enamel covers coronal dentin, cementum covers radicular dentin, and the two meet at the cervix.

- **Enamel** is the hardest tissue in the body; it is:
  - 96% inorganic matrix composed of **calcium hydroxyapatite crystals** and
  - 4% organic matrix consisting mostly of the protein **enamelin**.
- Enamel is manufactured by cells known as **ameloblasts**, which are not present after the tooth erupts into the oral cavity; therefore, enamel is acellular posteruption and cannot repair itself.
- **Dentin** is the second hardest tissue in the body.
  - Dentin is 65% to 70% inorganic matrix composed of **calcium hydroxyapatite crystals** and 30% to 35% **type I collagen fibers,** proteoglycans, glycoproteins, and bound water.
  - It is elaborated by cells known as **odontoblasts** that remain in their position in the pulp and continue to form dentin throughout the tooth's life.

- **Cementum** approximates bone in hardness.
  - Cementum is 45% to 50% inorganic matrix composed of **calcium hydroxyapatite crystals** and 50% to 55% type I collagen fibers, glycosaminoglycans, proteoglycans and bound water.
  - It is formed by cementoblasts that continue to manufacture cementum through the life of the tooth because the addition of cementum compensates for the erosion of enamel, thus maintaining the length of the tooth for proper occlusion.
- **Pulp** is a gelatinous, highly vascularized connective tissue that fills the **pulp cavity**, known as the **pulp chamber** in the crown of the tooth and **root canal** in the root of the tooth.
  - The peripheral layer of the pulp is composed of **odontoblasts**.
  - Deep to the odontoblasts is an acellular layer known as the **cell-free zone** and deep to that is a layer of fibroblasts and mesenchymal cells called the **cell-rich zone**.
  - The **core of the pulp** is a connective tissue proper and houses blood vessels, lymph vessels, and nerve fibers.
    - The nerve fibers are of two types: **autonomic** fibers that serve blood vessels and **sensory fibers** that conduct pain information from the pulp.

The root of each tooth is suspended in its bony housing, the **alveolus**, by a dense collagenous connective tissue ligament, the **periodontal ligament**. The cervix of each tooth is surrounded by gingiva whose epithelium forms a collar, the **junctional epithelium**, whose attachment to the cervical enamel creates occluding junctions, thus isolating the connective tissue of the gingiva from the oral cavity.

Odontogenesis (see Graphic 13-1)

Odontogenesis, tooth formation, begins at 6½ weeks of development as a horseshoe-shaped epithelial band, known as the **dental lamina**, and arises from the oral epithelium of both the maxillary and the mandibular processes. Ten epithelial swellings, known as **tooth buds**, form on the lingual aspect of each dental lamina and press into the surrounding ectomesenchyme, a **neural crest** derivative.

- Each tooth bud develops at a different rate to form a three-dimensional, three-layered epithelial structure, the **cap stage** of tooth development, composed of the **enamel organ** whose indentation is filled with ectomesenchymal cells, known as the **dental papilla**. The enamel organ and dental papilla together form the **tooth germ**.
    - The enamel organ's three layers are the **outer enamel epithelium** and **inner enamel epithelium** that form a rim, the **cervical loop**, at their junction, and the intervening spaces between the two epithelial layers are filled with cells known as **stellate reticulum**.
    - The concavity of the inner enamel epithelial layer is filled with ectomesenchymal cells, the dental papilla, which is responsible for the formation of **dentin** and the **pulp**.
    - Ectomesenchymal cells surrounding the tooth germ condense to form a connective tissue capsule, the **dental sac**, around the developing tooth germ. The dental sac is responsible for the formation of cementum, the periodontal ligament, and the bony alveolus.
    - A new epithelial growth develops from the dental lamina just lingually directed from the cap, known as the **succedaneous lamina**. This lamina grows deep into the ectomesenchyme, and its distal terminus will form a tooth bud that will give rise to the permanent replacement of the forming deciduous tooth.
    - A group of cells, most probably derived from the stellate reticulum, form a cluster against the inner enamel epithelium known as the **primary enamel knot**. Either these cells will undergo apoptosis during the cap stage or they will survive into the next stage of tooth development.
    - The inner enamel epithelial cells will differentiate into ameloblasts and will form the **enamel** of the tooth.
- As the cap enlarges and forms a fourth layer of cells, the stratum intermedium, located between the stellate reticulum and the inner enamel epithelium, the tooth germ is in the **bell stage** of odontogenesis.
    - If the enamel knot survives into the bell stage, the enamel organ rearranges itself to form a **premolar** or a **molar tooth**. If the enamel knot undergoes apoptosis during the cap stage, the developing tooth will be an **incisor or a canine tooth**.
    - During the late bell stage, the peripheral-most cells of the dental papilla

begin to differentiate into **odontoblasts** to start forming **dentin**.
    - In response to the formation of the odontoblasts, the cells of the inner enamel epithelium differentiate into **ameloblasts** to start forming **enamel**.
- Once the tooth germ forms dentin as well as enamel, odontogenesis has progressed into a new stage known as **apposition**.
    - The **appositional stage** of tooth development is responsible for the formation of the crown of the tooth.
- After the enamel of the crown is completely formed, odontogenesis enters its new phase, namely, **root formation**.
    - This process occurs simultaneously with **eruption**, in that as the root(s) of the tooth increase(s) in length, the tooth moves toward the oral cavity and will erupt through the connective tissue and eventually the oral epithelium.
    - Once the tooth reaches the oral cavity, it will continue to erupt at a rapid pace until it contacts its opposite in the other arch.
    - It is important to understand that the root does not push the tooth into its position in the oral cavity; instead, osteoblasts on the floor of the alveolus form more bone and this osteogenesis places forces on the developing root that cause its eruption. Additionally, the roof of the bony crypt surrounding the developing bone becomes resorbed by osteoclastic activity providing space for the erupting tooth.

Tongue

The **tongue** is a mucosal-invested moveable, muscular structure that has three regions, the root (base), the anterior two-thirds and posterior one-third, where the two together are known as the body (see Graphic 13-2).

- The **root** anchors the tongue into the hyoid bone, the posterior aspect of the oral cavity and the pharynx.
- The **body** is freely moving in the oral cavity and its dorsal surface (facing the palate) is divided into an anterior 2/3 and a posterior 1/3 by a shallow, posteriorly directed V-shaped groove, the **sulcus terminalis**, whose apex is a shallow depression, the **foramen cecum**. The dorsum of the posterior 1/3 of the tongue has crypts that burrow into the submucosal lymphoid tissue,

the **lingual tonsil**.

- During embryogenesis, the **thyroglossal duct**, which will form the thyroid gland, originates from the foramen cecum.

The dorsum of the tongue is covered by **masticatory mucosa** sporting **lingual papillae**, and the ventral surface is covered by **lining mucosa**. The core of the tongue is composed of two groups of skeletal muscle, the **intrinsic group** and the **extrinsic group**, interspersed with connective tissue and three pairs of minor salivary glands, **posterior mucous glands**, **glands of von Ebner** (purely serous glands), and **Blandin-Nuhn glands** (mixed glands).

Lingual Papillae

The four types of **lingual papillae** are outgrowths of the mucosa of the dorsal surface.

- **Filiform papillae** are the most numerous and they are conical in shape, they have no taste buds, and their stratified squamous epithelium is **highly keratinized**.
- **Fungiform papillae** are mushroom-shaped and possess a few **taste buds** on their free surface. The epithelium of fungiform papillae is stratified squamous nonkeratinized.
- **Foliate papillae** are located on the posterolateral aspects of the anterior 2/3 of the tongue. They present as shallow furrows that possess taste buds for the first 2 years of life after which the taste buds degenerate. Glands of von Ebner release their secretion into the furrows.
- The 12 or so **circumvallate papillae**, located just anterior to sulcus terminalis, possess numerous **taste buds** and are surrounded by a deep, moat-like furrow. Glands of von Ebner release their serous secretion into the bottom of the moat-like depression.

Taste Buds (Graphic 13-2)

Each taste bud is barrel-shaped, is completely intraepithelial, and is composed of 60 to 80 spindle-shaped neuroepithelial cells that are of four types:

- **basal cells** (**type IV**), which act as regenerative cells;
- **dark cells** (**type I cells**), which probably arise directly from basal cells and mature into
- **light cells** (**type II**); and
- **intermediate cells** (**type III cells**), which will undergo apoptosis and die.

The classical description, as viewed with the light microscope, describes three types of cells, short basal cells (type IV), lightly staining sustentacular cells (types II and III), and dark neuroepithelial cells (type I).

The complete life cycle of these cells is about 10 days and they are continuously replaced by basal cell derivatives. The cells are compacted together and form an opening known as a **taste pore** at the epithelial surface. Basally, cell types I, II, and III form **synaptic contacts** with nerve fibers; apically, they possess long microvilli known as **taste hairs**, which pass through the taste pore and are exposed to the moist environment of the oral cavity.

Histophysiology

I. TISSUE INTERACTION IN ODONTOGENESIS

There appears to be repetitive patterns during tooth development that involve only a few factors, gene products, signaling networks, and molecular pathways whose permutations and combinations guide not only the general process of odontogenesis but also the morphology of the specific tooth being developed. These factors and gene products include the following: **fibroblast growth factor-8**, **transforming growth factor** β, as well as **Wnt** and **sonic hedgehog** expressed in the oral ectoderm. In response, ectomesenchymal cells of the embryonic connective tissue express **bone morphogenetic protein** and gene products of **MSX-1** and **MSX-2** to achieve incisor and canine odontogenesis, whereas premolar and molar tooth development requires the expression of the homeobox transcription factors **DLX-1 (Distal-less** gene first discovered in and preserved from the fruit fly) and **DLX-2** by the ectomesenchymal cells.

Once the ectomesenchymal cells become activated, they assume inductive capacity and cause the epithelially derived cells to differentiate into cells capable of elaborating enamel. However, the communication remains bidirectional, in that enamel producing cells will induce cells of the mesenchymal component to differentiate and become odontoblasts, cells with the capability to produce dentin. This reciprocal relationship is based on communication across the basement membrane and requires the presence of **fibroblast growth factor-8**.

The process of morphodifferentiation is responsible for the establishment of the template of the presumptive tooth; that is, the enamel organ will assume the

shape of an incisiform, caniniform, or molariform tooth. It has been recently discovered that this event is controlled by the **primary enamel knot**. It appears that the ectomesenchymal cells of the dental papilla induce the cells of the primary enamel knot to begin to express signaling molecules, thus transforming the primary enamel knot into one of the principal signaling centers of tooth morphogenesis.

Cells of the primary enamel knot synthesize and release **bone morphogenetic protein-2**, **bone morphogenetic protein-4**, **sonic hedgehog**, **fibroblast growth factor-4**, as well as the gene products of **Wnt** and **sonic hedgehog** at specific time intervals, thus establishing a pattern of inductive events, resulting in the formation of teeth with cusps. However, the cells of the primary enamel knot require the presence of **epidermal growth factor (EGF)** and **fibroblast growth factor-4 (FGF-4)**; otherwise, their cells undergo apoptosis and die. Therefore, the primary enamel knot is responsible for cusp formation but in such a fashion that **secondary enamel knots** will appear in regions where additional cusps will be formed; however, once the cusp pattern is established, EGF and FGF-4 are removed and BMP-4 is expressed. Consequently, the cells of the primary and secondary enamel knots die and those structures are no longer able to exert any influence on odontogenesis.

Moreover, the primary enamel knot of presumptive teeth, such as incisors that will not develop cusps, never becomes a principal signaling center; instead, its cells, instructed probably by the expression of BMP-4, undergo apoptosis and die during the cap stage.

II. TASTE PERCEPTION

Taste perception is performed by small, barrel-shaped, intraepithelial structures known as **taste buds**, located mostly on the dorsal surface of the tongue, though present also on the soft palate and pharynx. They are composed of 60 to 80 spindle-shaped neuroepithelial cells that are of four types,

- **basal cells** (**type IV**) that act as regenerative cells,
- **dark cells** (**type I cells**) that probably arise directly from basal cells and mature into
- **light cells** (**type II**), and
- **intermediate cells** (**type III cells**) that will undergo apoptosis and die.

The complete life cycle of these cells is about 10 days and they are

continuously replaced by basal cell derivatives. The cells are compacted together and form an opening, known as a **taste pore**, at the epithelial surface. Basally, cell types I, II, and III form **synaptic contacts** with nerve fibers, and apically, they possess long microvilli, known as **taste hairs**, that pass through the taste pore and are exposed to the moist environment of the oral cavity. The taste hairs have **taste receptors** that bind dissolved chemicals from the food, known as **tastants**, resulting in opening of ion channels. The end result is that the neuroepithelial cells become activated, releasing neurotransmitter substances at their synaptic junctions with the nerve fibers. The central nervous system then registers the signal and interprets the taste that was sensed by the taste bud.

There are several types of taste receptors some of which (**sweet**, **bitter**, and **umami**) require **G protein–linked receptors** embedded in the plasmalemmae of the taste hairs. Two of the following genes are responsible for the synthesis of receptors that recognize the tastes sweet and umami, namely, **T1R1**, **T1R2**, and **T1R3**, whereas bitter is recognized by a large number of T2R receptors, the most common of which is **T2R38**. Sour and salt tastes are recognized by taste hair that possesses **hydrogen ion channels** and **sodium ion channels**, respectively. Individuals who can taste fat possess cluster of differentiation molecules (CD36) in the plasmalemmae of their taste hairs.

CLINICAL CONSIDERATIONS

Herpetic Stomatitis

Herpetic stomatitis, a relatively common disease caused by the herpes simplex virus (HSV) type I, is distinguished by painful **fever blisters** appearing on or in the vicinity of the lips. This is a recurring disease since the virus, in its dormant phase, inhabits the trigeminal ganglion. It travels along the axon to cause the appearance of the blisters. During the active stage, the patient is highly contagious, since the virus is shed via the seeping clear exudate.

Caries

Caries, or cavities, are formed by the action of acid-secreting bacteria that adhere to very small defects or irregularities of the enamel surface. The acids formed by the bacteria decalcify the enamel, providing larger defects that can house a much larger number of the proliferating bacteria with the formation of more acid and decalcification of more of the enamel. The carious lesion is pain-free until it reaches the underlying dentin. Since the most sensitive region

of dentin is at the dentinoenamel junction, the tooth is sensitive to heat, cold, mechanical contact, and sweets. Continued bacterial activity, without the intervention of a dental health professional, could cause eventual loss of the tooth and perhaps even more serious sequelae.

Hemorrhage of the Pulp

Darkening of a tooth may be due to hemorrhage of the pulp. Although frequently the pulp is damaged severely enough that it can no longer be saved, a dental professional should be consulted because tooth discoloration does not necessarily require root canal therapy.

Necrotizing Ulcerative Gingivitis

Necrotizing ulcerative gingivitis is an acute ulcerative condition of the gingiva with accompanying necrosis, halitosis, erythematous appearance, and moderate to severe pain. Fever and regional lymphadenopathy may also be evident. This is usually a disease of the young adult who is experiencing stress and is not particularly attentive to dental hygiene. Frequently *Treponema vincentii* and fusiform bacilli are present in large numbers, and they are also believed to be causative agents of the condition.

Spindle Cell Carcinoma

Spindle cell carcinoma is a modified type of squamous cell carcinoma where the histologic appearance of the malignant epithelial cells is spindle-shaped, resembling fibroblasts. It is highly aggressive, resulting in a survival rate of only 40% after 2 years. Spindle cell carcinoma is more commonly present in males 60 years of age or older and, in the oral region, this tumor is usually restricted to the gingiva, tongue, and lower lip. The most common causative agents of spindle cell carcinoma are alcoholism, tobacco use, and poor oral hygiene. Diagnostic features include painful inflammation, ulcers that do not heal readily, and growths that may be as large as 10 cm in diameter.

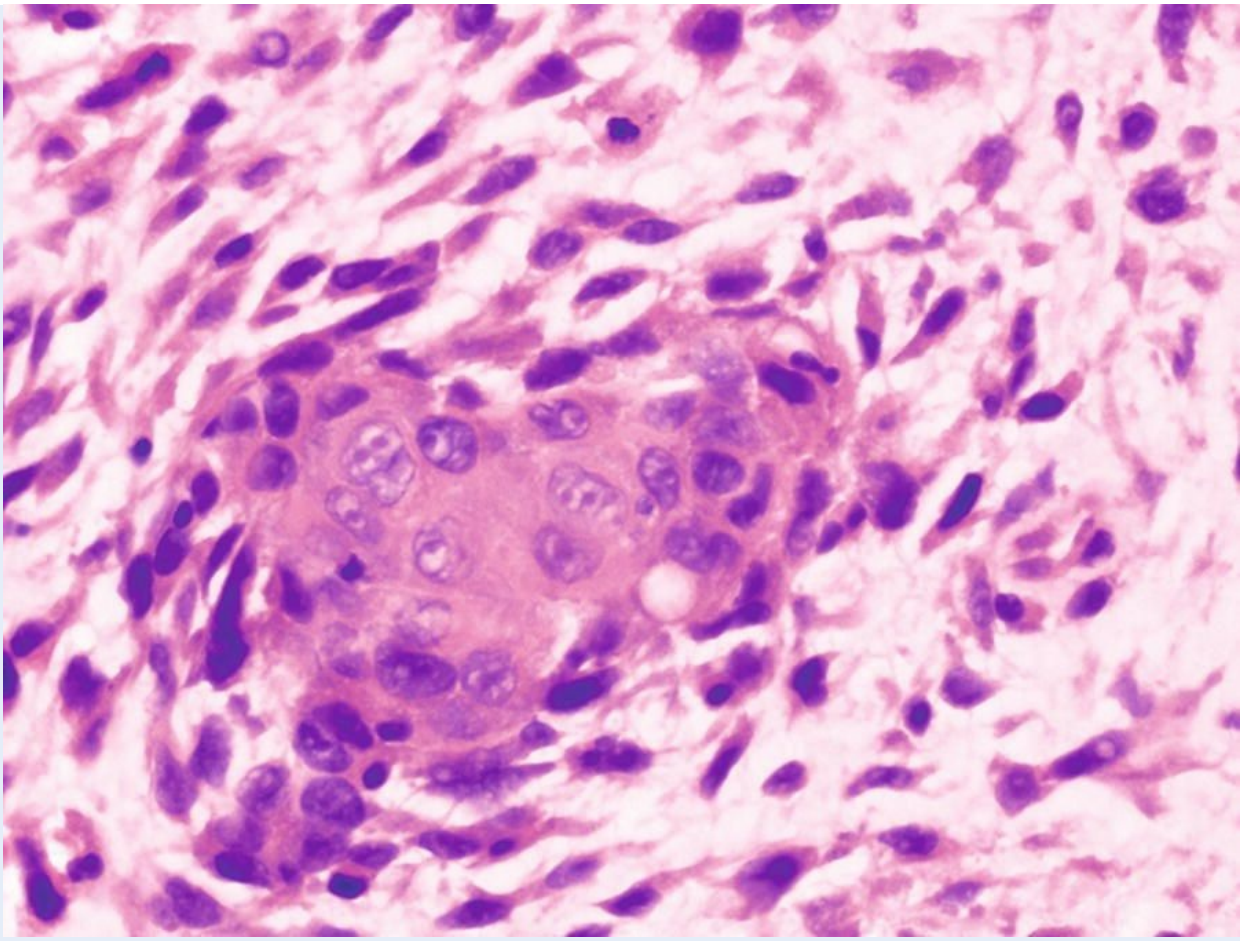

This light microscopic image from a patient with spindle cell carcinoma diplays both epithelioid and spindle-shaped malignant cells. (Reprinted from Mills SE, et al., eds. Sternberg's Diagnostic Surgical Pathology, 6th ed. Philadelphia: Lippincott Williams & Wilkins, 2015. p. 872, with permission.)

Odontomas

Odontomas are hamartomatous anomalies (developmental malformations) that appear to be malignant, but, fortunately, they are benign. These are the most frequent tumor-like structures of the maxillary and mandibular arches and they arise from remnants of embryonic odontogenic tissues, forming tooth-like structures that are frequently calcified and display a haphazard arrangement. They are usually asymptomatic and are discovered on radiographs taken during routine dental examinations. Complex odontomas do not pose a significant health risk.

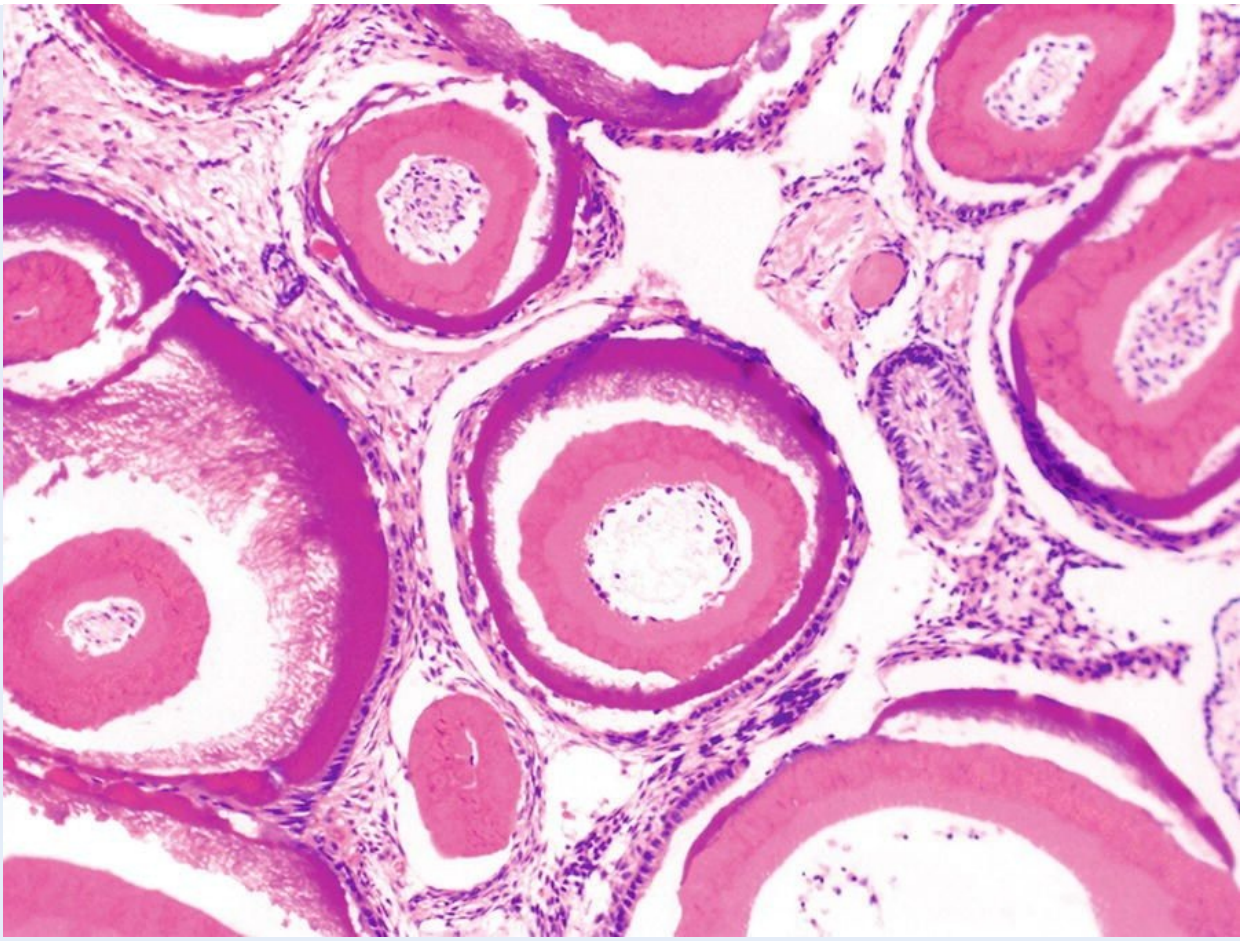

This light microscopic image from a patient with complex odontoma diplays the presence of dentin, enamel, and pulp-like tissues scattered in a haphazard manner. (Reprinted from Mills SE, et al., eds. Sternberg's Diagnostic Surgical Pathology, 6th ed. Philadelphia: Lippincott Williams & Wilkins, 2015. p. 886, with permission.)

GRAPHIC 13-1 Tooth and Tooth Development

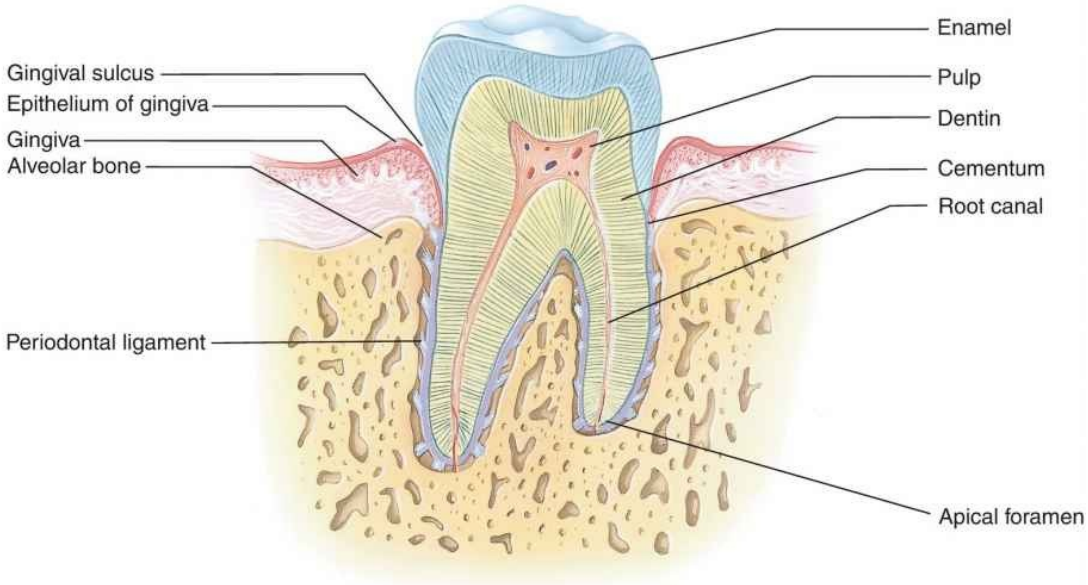

Tooth

The tooth, composed of a crown and root, is suspended in its bony socket, the alveolus, by a dense, collagenous connective tissue, the **periodental ligament**. The crown of the tooth consists of two calcified tissues, **dentin** and **enamel**, whereas the root is composed of dentin and **cementum**. The pulp chamber of the crown and the root canal of the root are continuous with one another. They are occupied by a gelatinous connective tissue, the **pulp**, which houses blood and lymph vessels, nerve fibers, connective tissue elements, as well as **odontoblasts**, the cells responsible for the maintenance and repair of dentin. Vessels and nerves serving the pulp enter the root canal via the **apical foramen**, a small opening at the apex of the root.

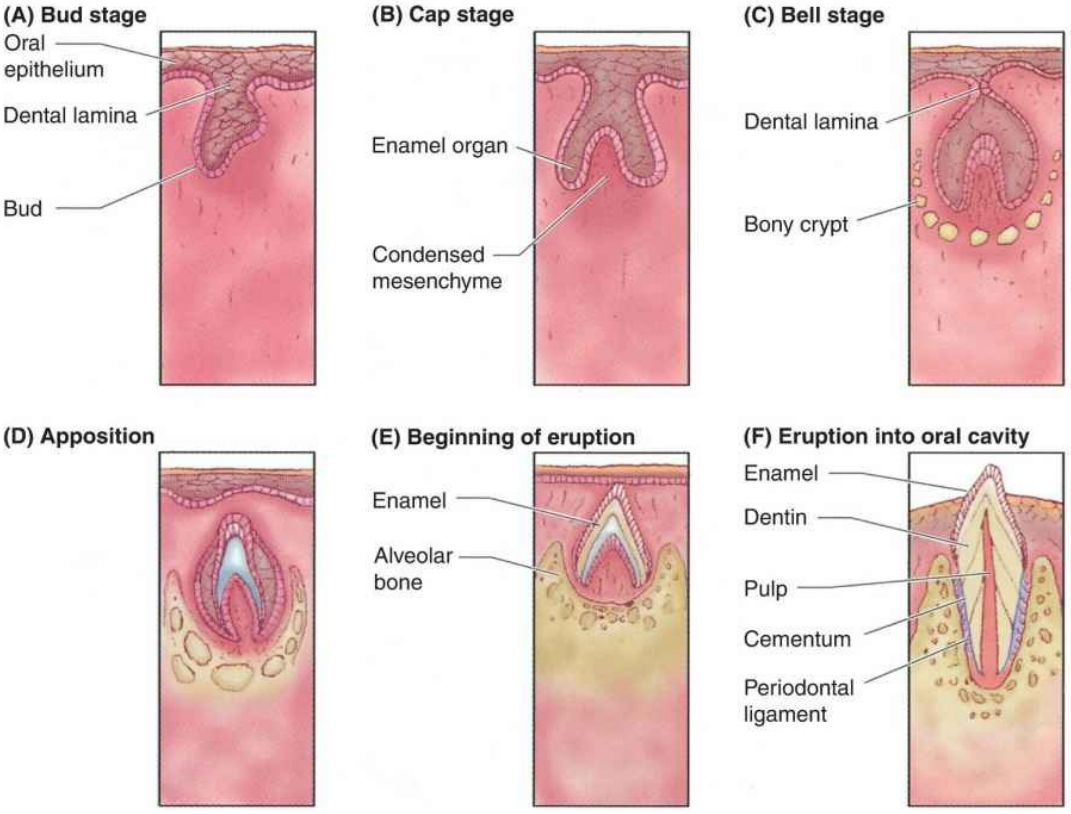

GRAPHIC 13-2 Tongue and Taste Bud

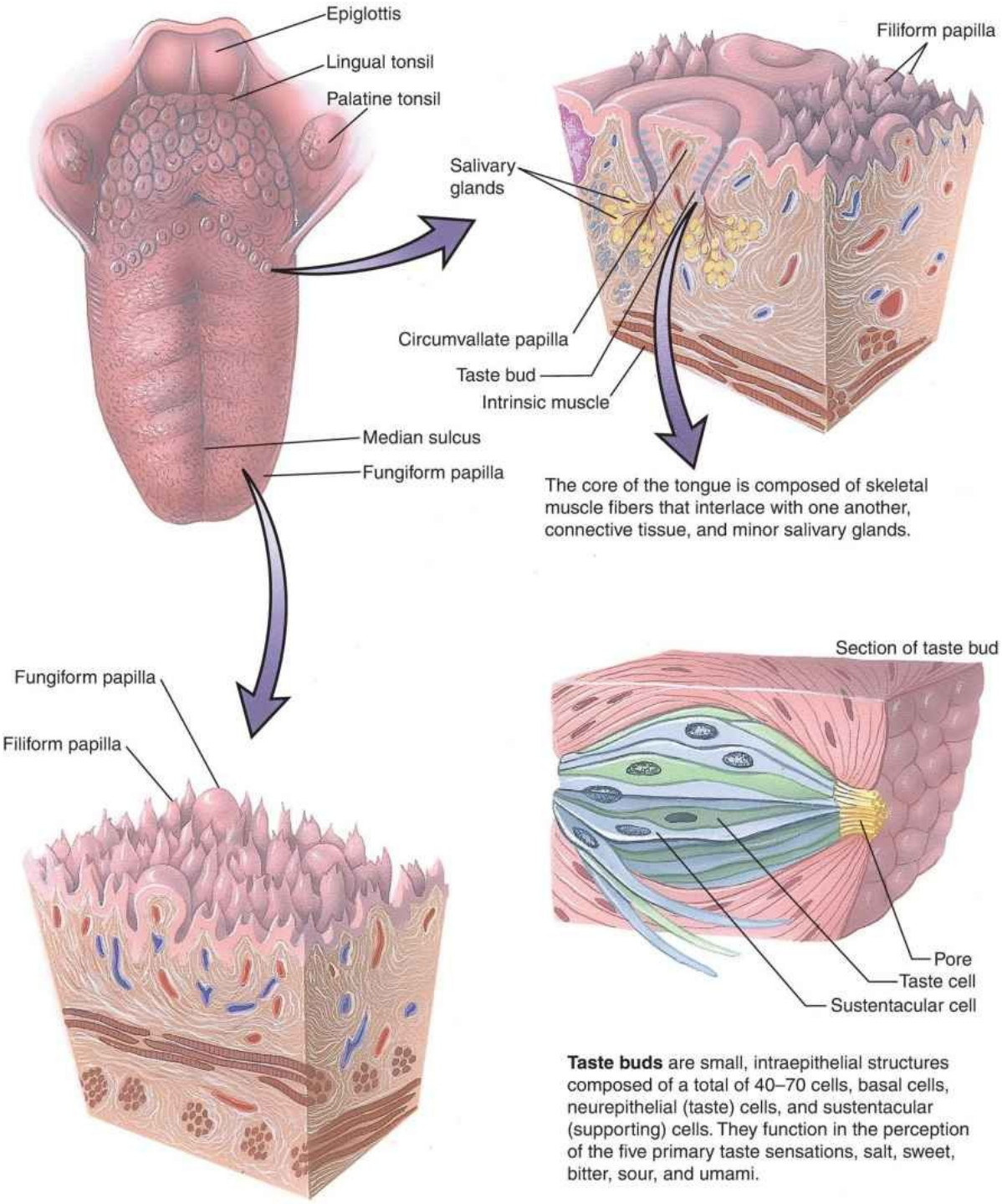

The dorsal surface of the tongue is subdivided into an anterior two-thirds, populated by the four types of lingual papillae, and a posterior one-third housing the lingual tonsils. The two regions are separated from one another by a "V-shaped" depression, the sulcus terminalis. **Filiform papillae** are short, conical, and highly keratinized. **Fungiform papillae** are mushroom-shaped, and the dorsal aspect of their epithelia houses three to five taste buds. **Circumvallate papillae**, the largest of the lingual papillae, are 6–12 in number. Each circumvallate papilla is depressed into the surface of the tongue and is surrounded by a moat-like trough. The lateral aspect of the papilla as well as the lining of the trough houses numerous taste buds. **Foliate papillae** are located on the lateral aspect of the tongue.

PLATE 13-1 Lip

FIGURE 1 Lip. Human. Paraffin section. ×14.

The human lip presents three surfaces and a core (C). The external surface is covered by skin, composed of epidermis (E) and **dermis** (D). Associated hair follicles (*arrow*) and glands are evident. The **vermilion** (**red**) **zone** (VZ) is only found in humans. The high dermal papillae (*arrowheads*) carry blood vessels close to the surface, accounting for the pinkish coloration of this region. The internal aspect is lined by a wet, stratified, squamous, nonkeratinized **epithelium** (Ep), and the underlying connective tissue houses minor salivary glands. The core of the lip is composed of skeletal muscle interspersed with fibroelastic connective tissue.

FIGURE 2 Lip. Human. Internal aspect. Paraffin section. ×270.

The internal aspect of the lip is lined by a mucous membrane that is continuously kept moist by saliva secreted by the three major and numerous minor salivary glands. The thick epithelium (Ep) is a stratified squamous nonkeratinized type, which presents deep **rete ridges** (RR) that interdigitate with the **connective tissue papillae** (CP). The connective tissue is fibroelastic in nature, displaying a rich **vascular supply** (BV).

FIGURE 3 Lip. Human. External aspect. Paraffin section. ×132.

The external aspect of the lip is covered by thin skin. Neither the epidermis (E) nor the **dermis** (D) presents any unusual features. Numerous **hair follicles** (HF) populate this aspect of the lip, and **sebaceous glands** (Sg) as well as sweat glands are noted in abundance.

FIGURE 4 Lip. Human. Vermilion zone. Paraffin section. ×132.

The vermilion zone of the lip is covered by a modified skin composed of stratified squamous keratinized epithelium (Ep) that forms extensive interdigitations with the underlying **dermis** (D). Neither hair follicles nor sweat glands populate this area (though occasional sebaceous glands may be present). Note the cross-sectional profiles of **skeletal muscle fibers** (SM) and the rich **vascular supply** (BV) of the lip.

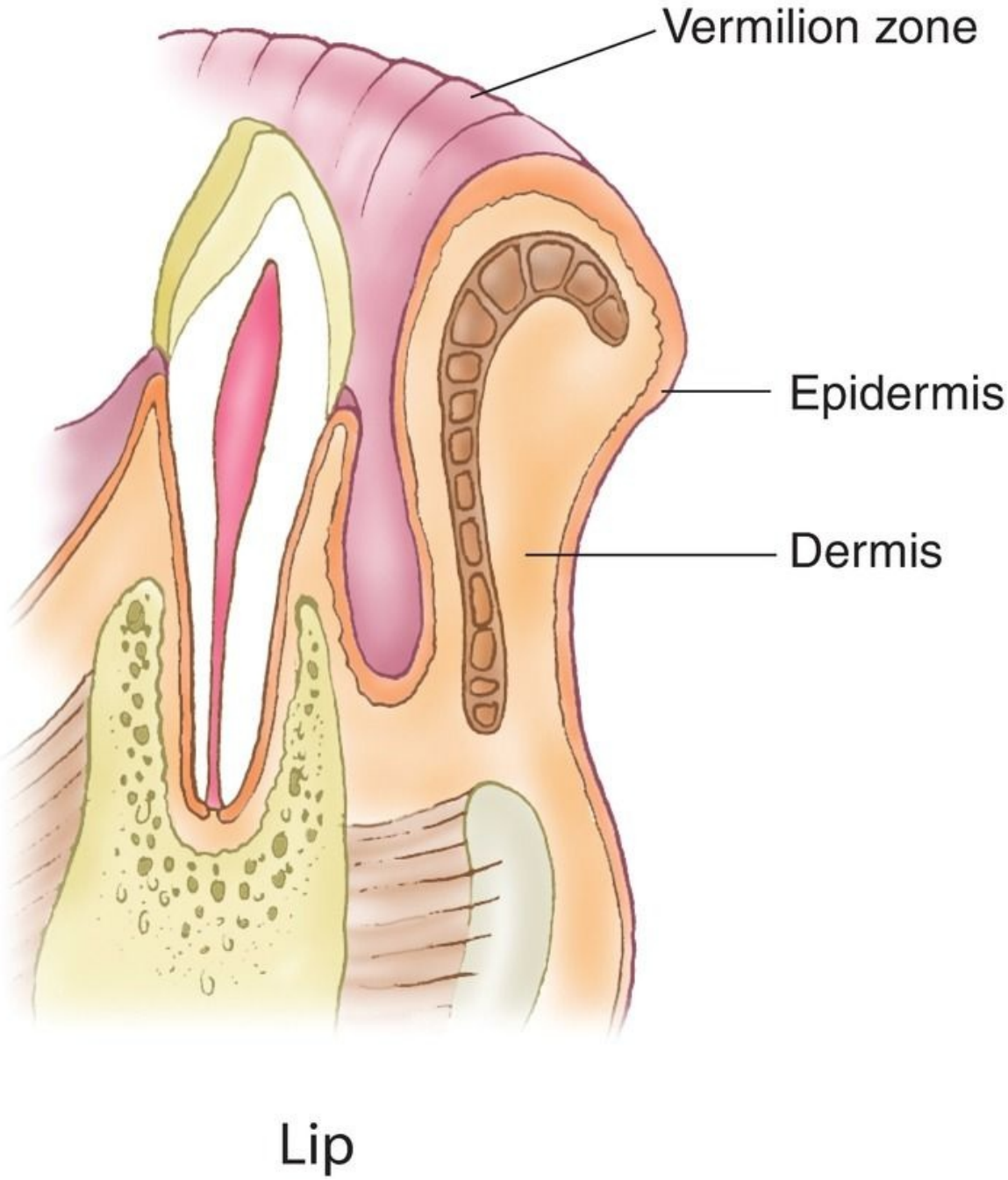

Lip

KEY

BV	vascular supply	**D**	dermis	**RR**	rete ridges
C	core	**E**	epidermis	**Sg**	sebaceous glands
CP	connective tissue papillae	**Ep**	epithelium	**SM**	skeletal muscle
		HF	hair follicles	**VZ**	vermilion (red) zone

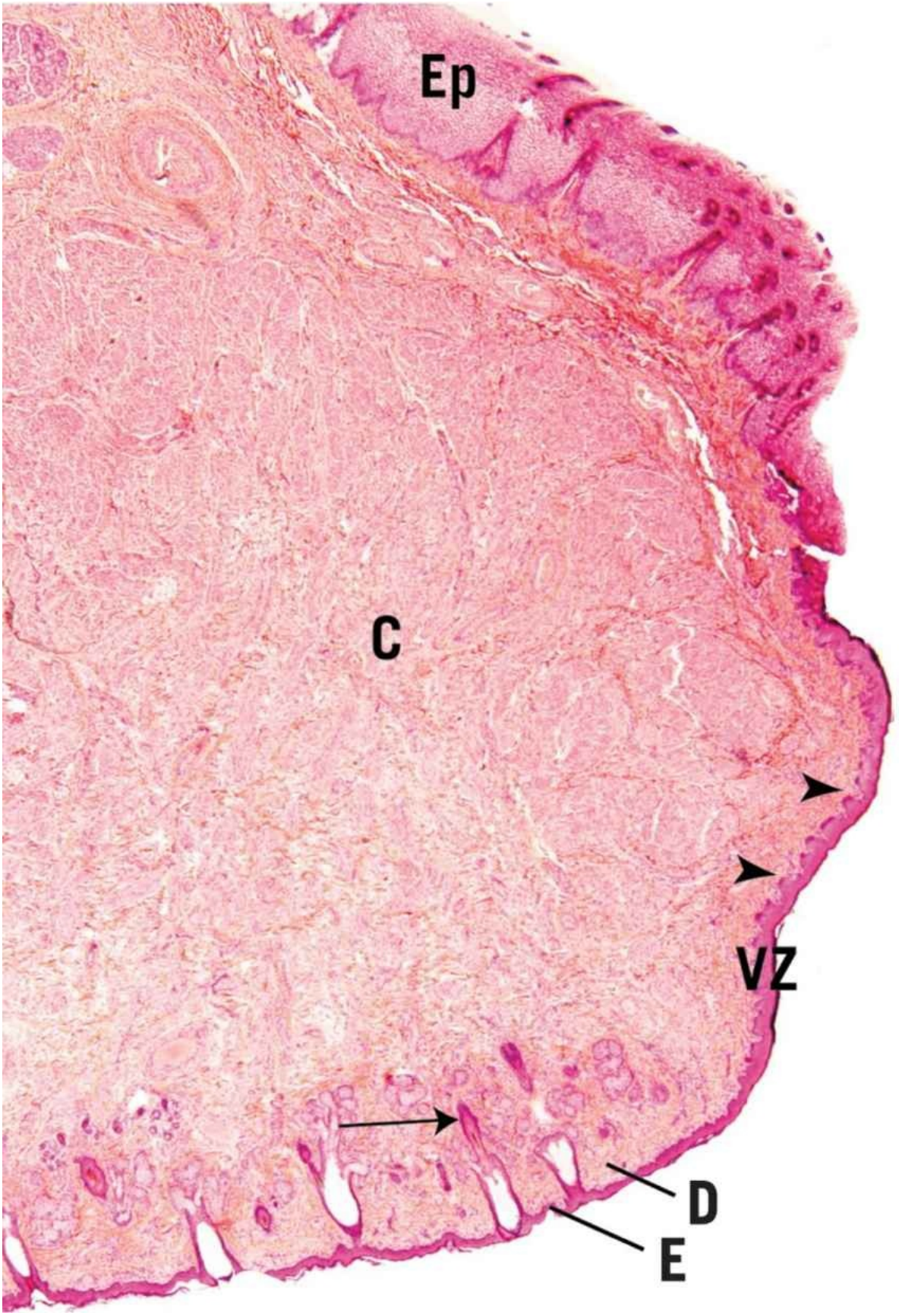
Ep
C
VZ
D
E

FIGURE 1

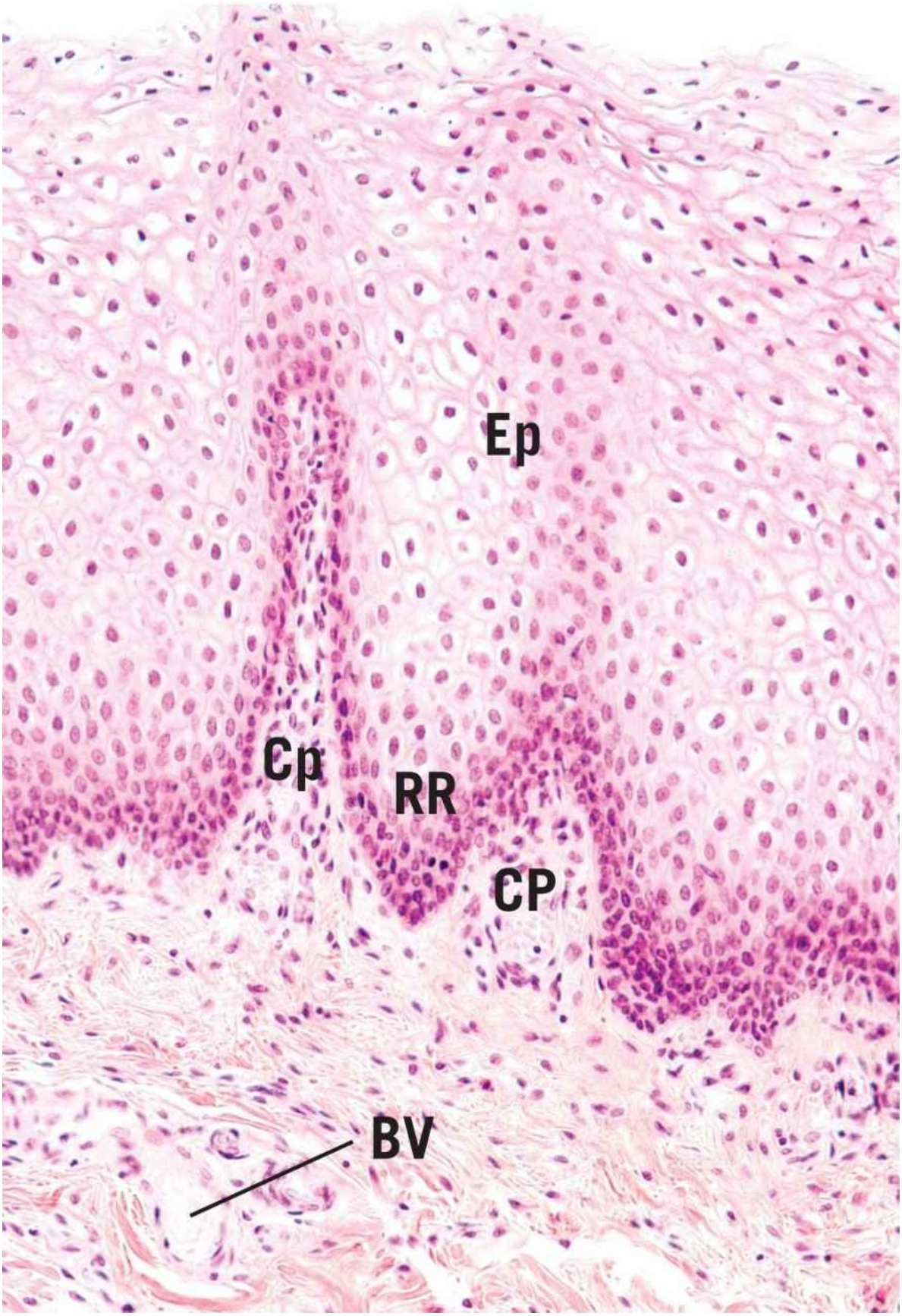
Ep
Cp
RR
CP
BV

FIGURE 2

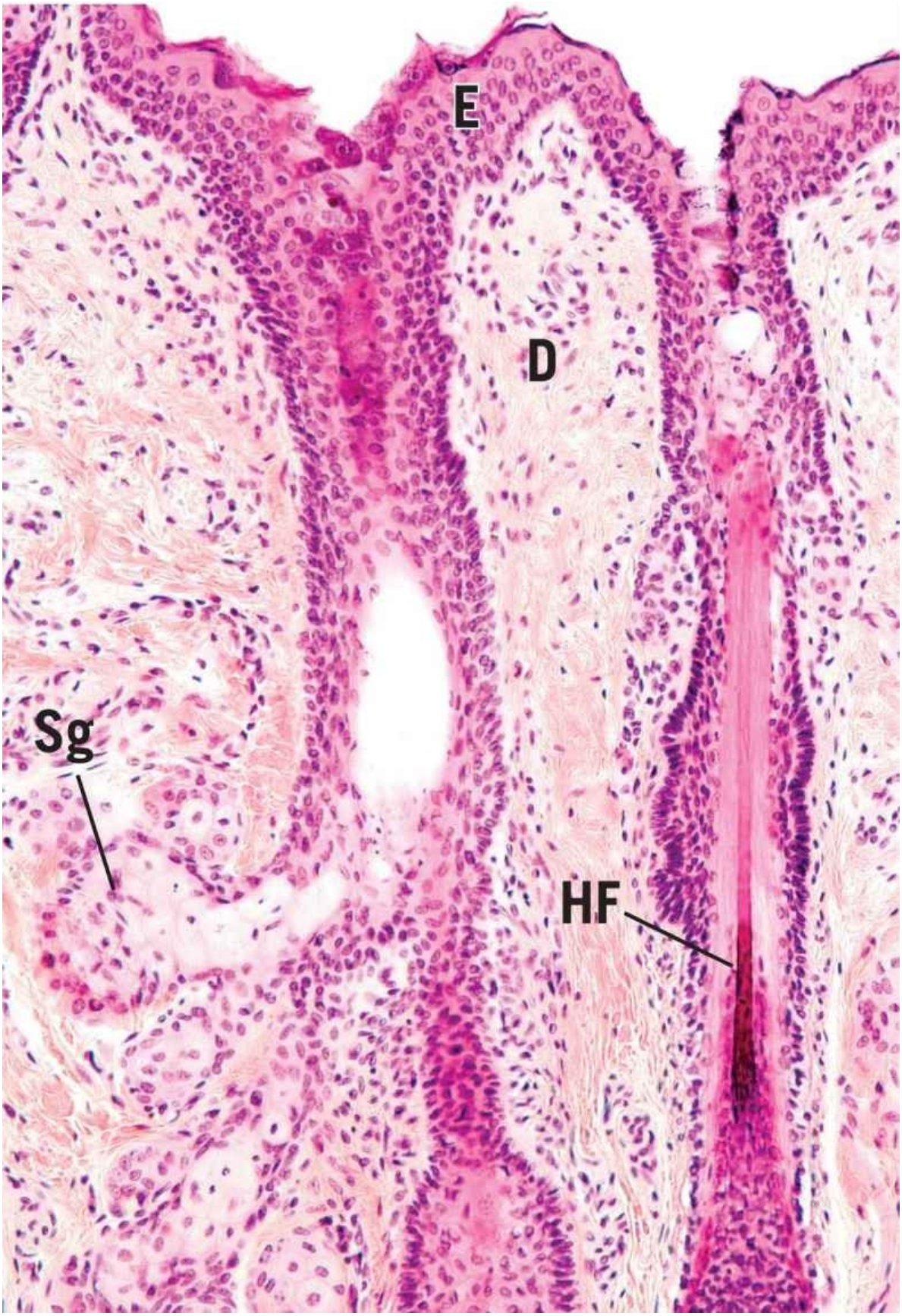
E
D
Sg
HF

FIGURE 3

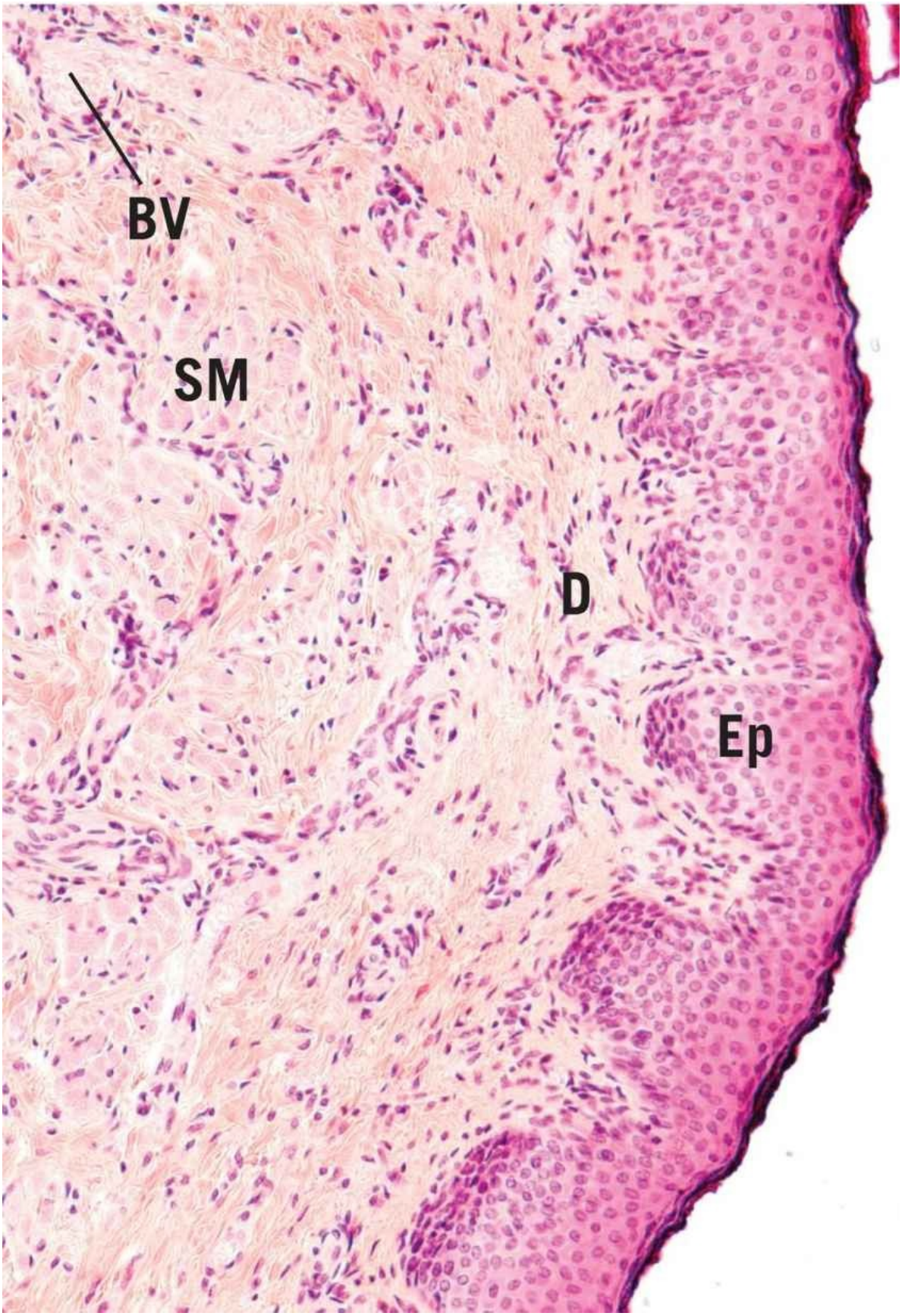
BV
SM
D
Ep

FIGURE 4

PLATE 13-2 Tooth and Pulp

FIGURE 1 Tooth. Human. Ground section. ×14.

The tooth consists of a crown, neck, and root, composed of calcified tissue surrounding a chamber housing a soft, gelatinous pulp. In ground section, only the hard tissues remain. The crown is composed of **enamel** (e) and **dentin** (d), whose interface is known as the **dentinoenamel junction** (DEJ). At the neck of the tooth, enamel meets **cementum** (c), forming the **cementoenamel junction** (CEJ). The **pulp chamber** (PC) is reduced in size as the individual ages. The gap in the enamel (*arrows*) is due to the presence of a carious lesion (cavity). A region similar to the *boxed area* is presented at a higher magnification in Figure 2.

FIGURE 2 Tooth. Human. Ground section. ×132.

This photomicrograph is a higher magnification of a region similar to the *boxed area* of the previous figure. The enamel (e) is composed of enamel rods (*arrows*), each surrounded by a rod sheath. Hypomineralized regions of enamel present the appearance of tufts of grass, **enamel tufts** (ET), which extend from the **dentinoenamel junction** (DEJ) partway into the enamel. **Dentin** (d), not as highly calcified as enamel, presents long, narrow canals, **dentinal tubules** (DT), which in the living tooth house processes of odontoblasts, cells responsible for the formation of dentin.

FIGURE 3 Pulp. Human. Paraffin section. ×132.

The pulp is surrounded by dentin (d) from which it is separated by a noncalcified **dentin matrix** (DM). The pulp is said to possess four regions: the **odontoblastic layer** (OL), the **cell-free zone** (CZ), the **cell-rich zone** (CR), and the **core** (C). The core of the pulp is composed of **fibroblasts** (F), delicate collagen fibers,

numerous **nerve bundles** (NB), and **blood vessels** (BV). Branches of these neurovascular structures reach the periphery of the pulp, where they supply the cell-rich zone and the odontoblasts with capillaries and fine nerve fibers.

FIGURE 4 Pulp. Human. Paraffin section. ×270.

This is a higher magnification of the lower right corner of the previous figure. Note the presence of blood vessels (BV) and **nerve fibers** (NF), as well as the numerous **fibroblasts** (F) of this gelatinous connective tissue.

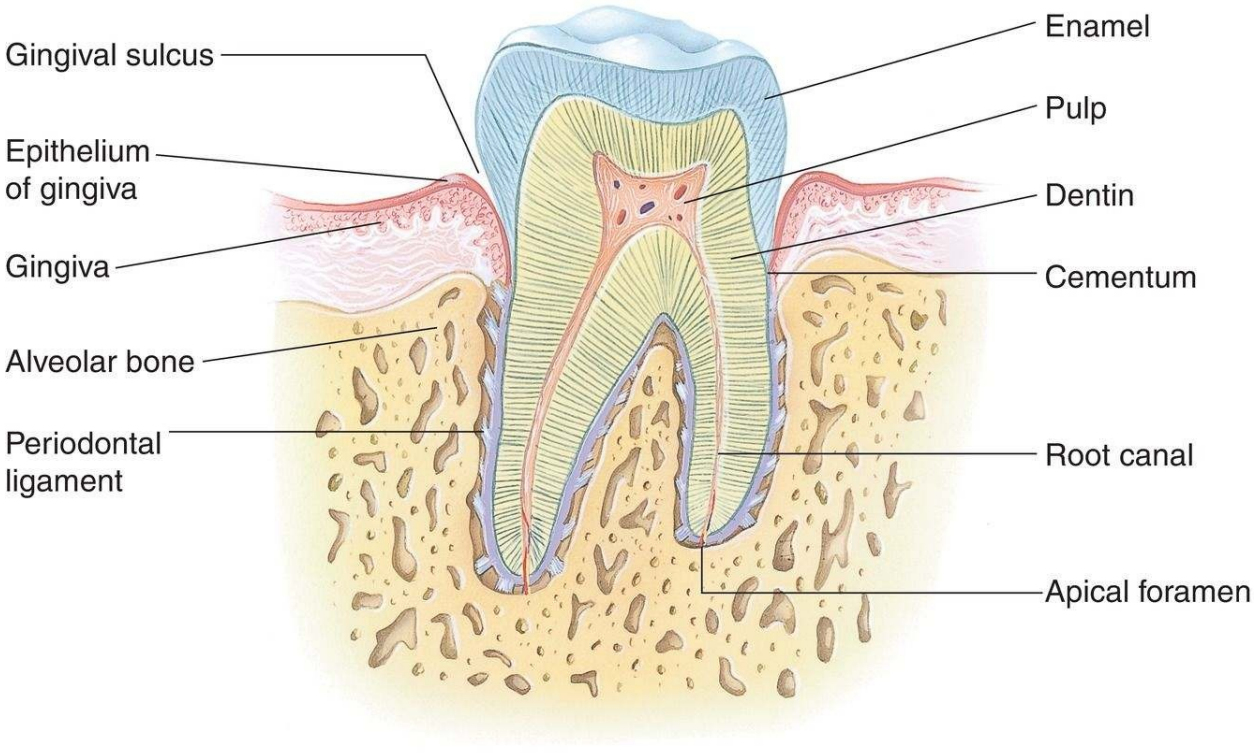

Tooth

KEY

BV	blood vessel	**CZ**	cell-free zone	**ET**	enamel tufts
C	core	**d**	dentin	**F**	fibroblasts
c	cementum	**DEJ**	dentinoenamel junction	**NB**	nerve bundles
CEJ	cementoenamel junction	**DM**	dentin matrix	**OL**	odontoblastic layer
CR	cell-rich zone	**DT**	dentinal tubule	**PC**	pulp chamber
		e	enamel		

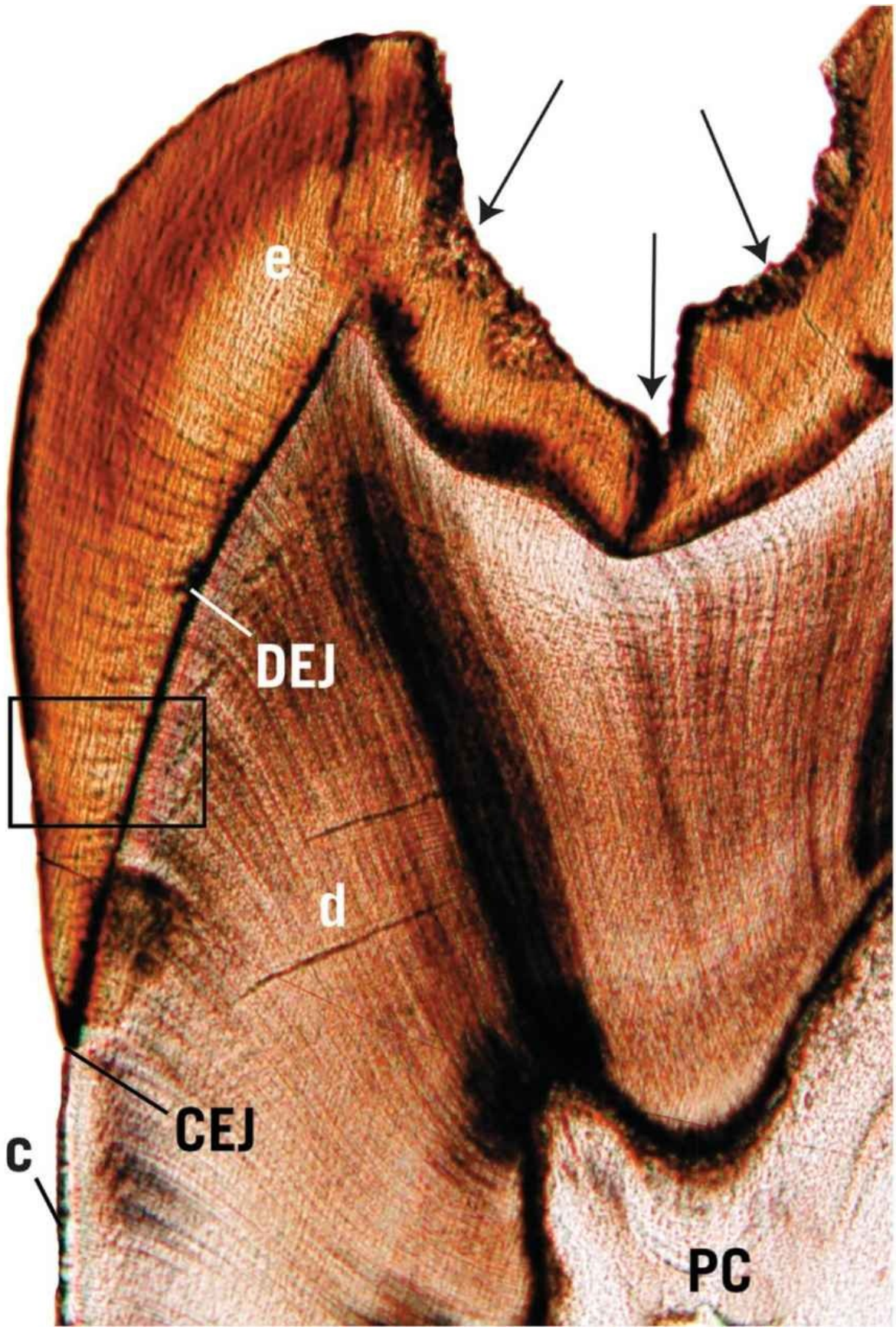
e
DEJ
d
CEJ
c
PC

FIGURE 1

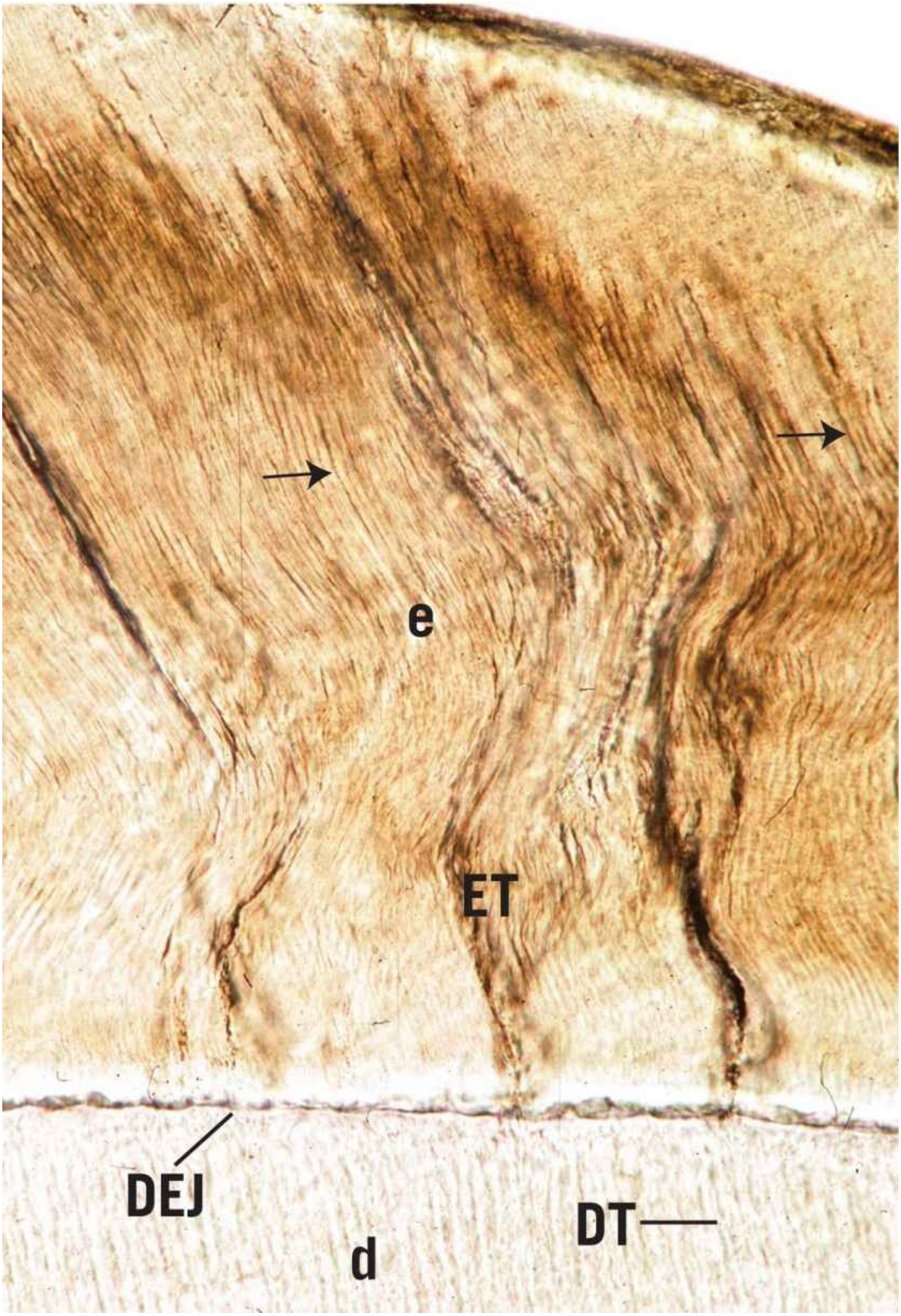
e
ET
DEJ
d
DT

FIGURE 2

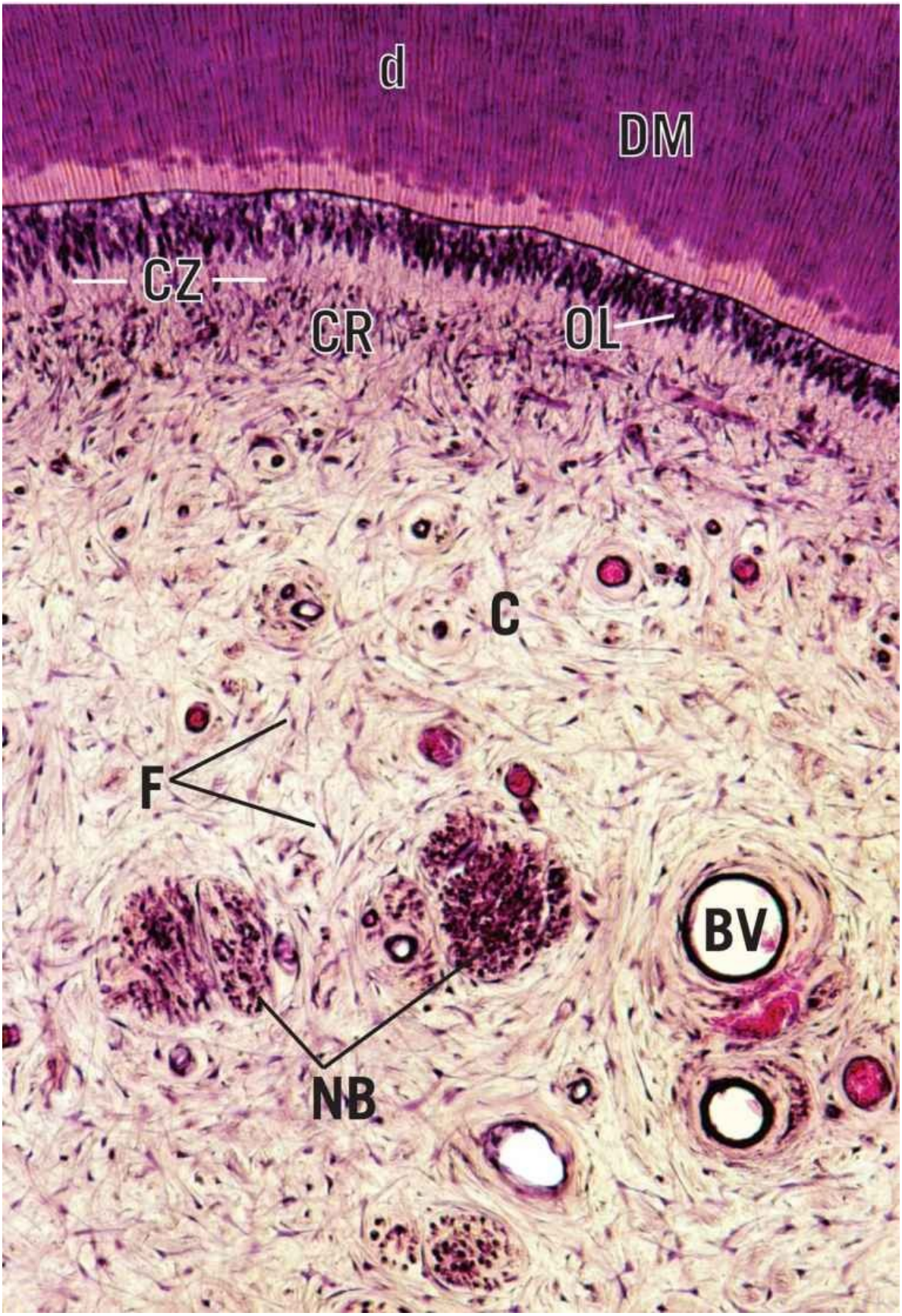
d
DM
CZ
CR
OL
C
F
BV
NB

FIGURE 3

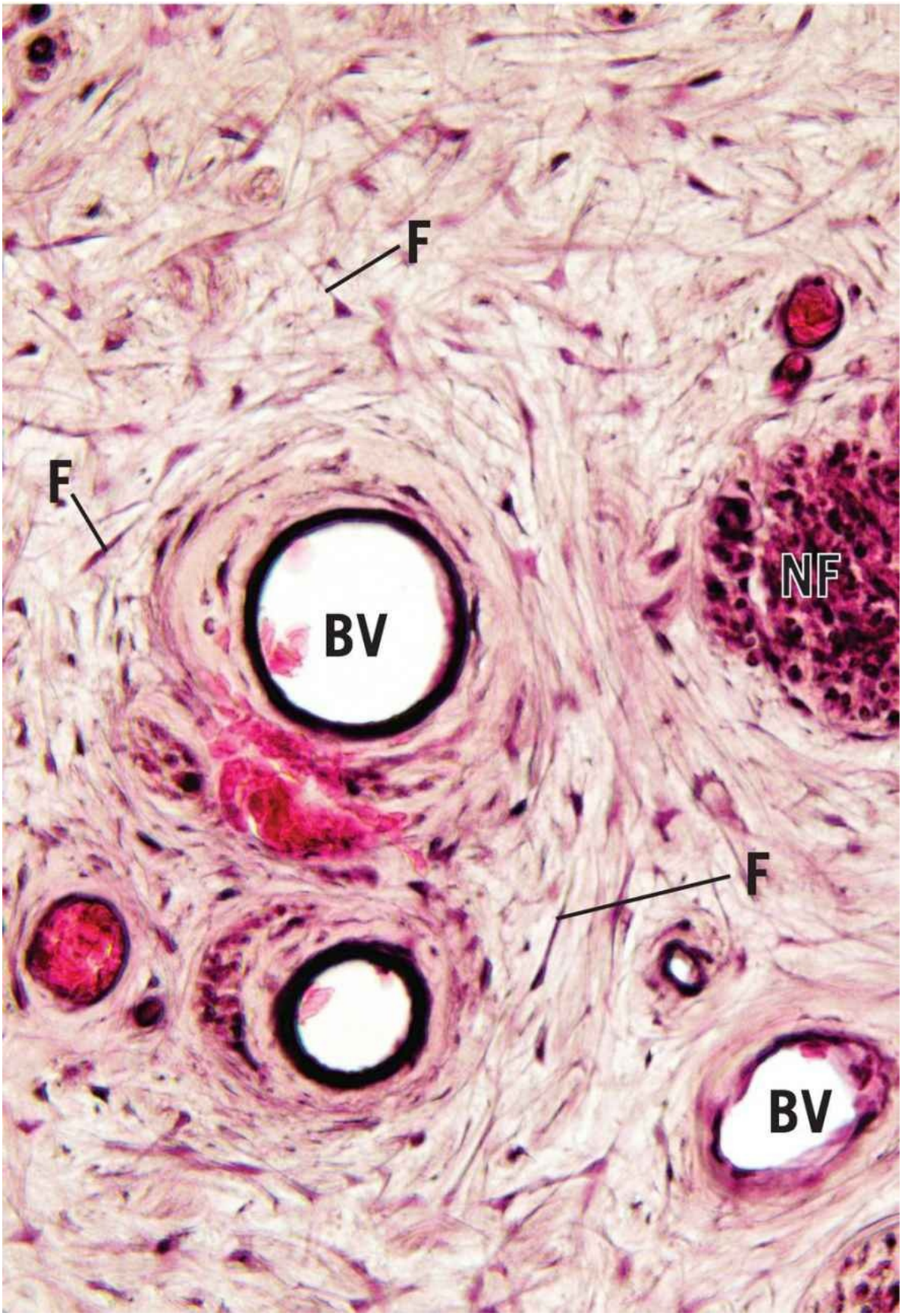
F
F
BV
NF
F
BV

FIGURE 4

PLATE 13-3 Periodontal Ligament and Gingiva

FIGURE 1 Periodontal ligament. Human. Paraffin section. ×132.

The root of the tooth, composed of dentin (d) and **cementum** (c), is suspended in its **alveolus** (A) by a collagenous tissue, the **periodontal ligament** (PL). The strong bands of **collagen fibers** (CF) are embedded in the bone via **Sharpey's fibers** (SF). **Blood vessels** (BV) from the bone enter and supply the periodontal ligament. The dentinocemental junction (*arrows*) is clearly evident. Near the apex of the root, the cementum becomes thicker and houses cementocytes.

FIGURE 2 Periodontal ligament. Human. Paraffin section. ×270.

The root of the tooth, composed of dentin (d) and **cementum** (c), is suspended in its bony **alveolus** (A) by fibers of the **periodontal ligament** (PL). Note that this photomicrograph is taken in the region of the **crest** (cr) of the alveolus, above which the periodontal ligament is continuous with the connective tissue of the **gingiva** (G). Note that both the gingiva and the periodontal ligament are highly vascular, as evident from the abundance of **blood vessels** (BV).

FIGURE 3 Gingiva. Human. Paraffin section. ×14.

This is a decalcified longitudinal section of an incisor tooth; thus, all of the calcium hydroxyapatite crystals have been extracted from the tooth and from its bony **alveolus** (A). Since enamel is composed almost completely of calcium hydroxyapatite crystals, only the space where enamel used to be, the **enamel space** (ES), is represented in this photomicrograph. The **crest** (cr) of the alveolus is evident, as are the **periodontal ligament** (PL) and the **gingiva** (G). The **gingival margin** (GM), **free gingiva** (FG), **attached gingiva** (AG), **sulcular**

epithelium (SE), **junctional epithelium** (JE), and **alveolar mucosa** (AM) are also identified.

FIGURE 4 Gingiva. Human. Paraffin section. ×132.

This photomicrograph is a higher magnification of the gingival margin region of the previous figure. Note that the enamel space (ES) is located between the **dentin** (d) of the incisor tooth's crown and the **junctional epithelium** (JE). The **sulcular epithelium** (SE) of the **free gingiva** (FG) borders a space known as the **gingival sulcus** (GS), which would be clearly evident if the enamel were still present in this photomicrograph. Observe the well-developed interdigitations of the epithelium and connective tissue, known as the rete apparatus (*arrows*) of the **free gingiva** (FG) and **attached gingiva**, indicative of the presence of abrasive forces that act on these regions of the oral cavity.

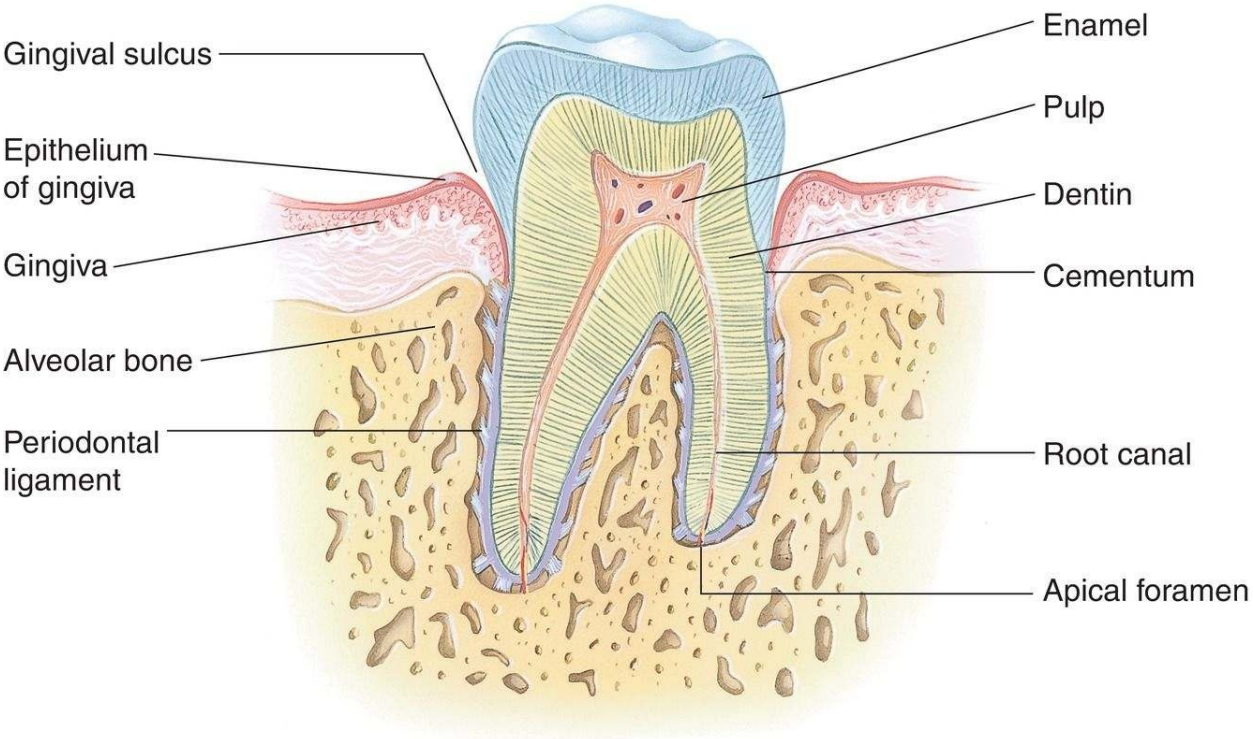

Tooth

KEY

A	alveolus	**CF**	collagen fibers	**GM**	gingival margin
AM	alveolar mucosa	**d**	dentin	**GS**	gingival sulcus
AT	attached gingiva	**DEJ**	dentinoenamel junction	**JE**	junctional epithelium
BV	blood vessel	**DT**	dentinal tubule	**PC**	pulp chamber
c	cementum	**ES**	enamel space	**PL**	periodontal ligament
cr	crest of alveolus	**ET**	enamel tufts	**SE**	sulcular epithelium
CEJ	cementoenamel junction	**FG**	free gingiva		
		G	gingiva		

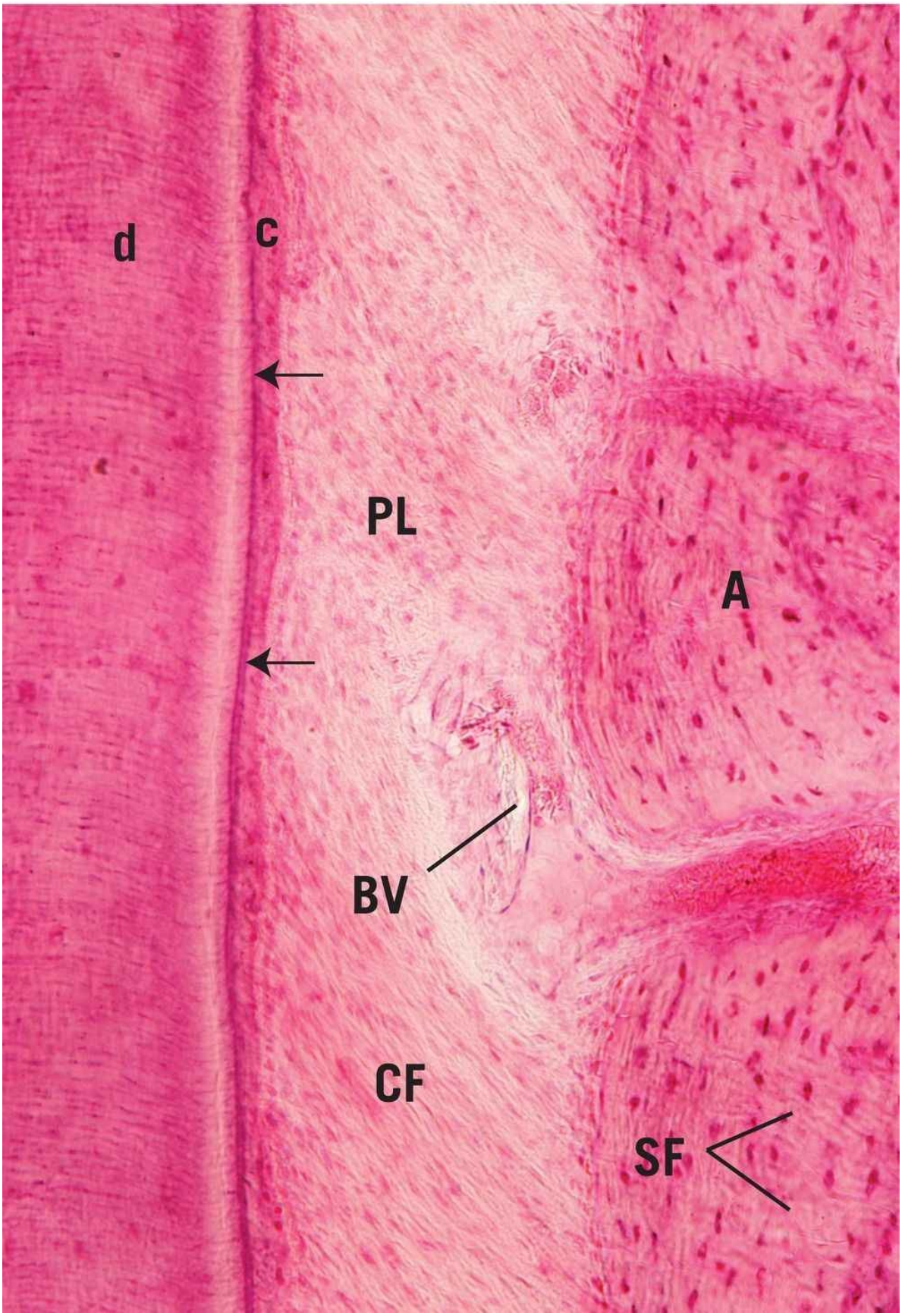
d
c
PL
A
BV
CF
SF

FIGURE 1

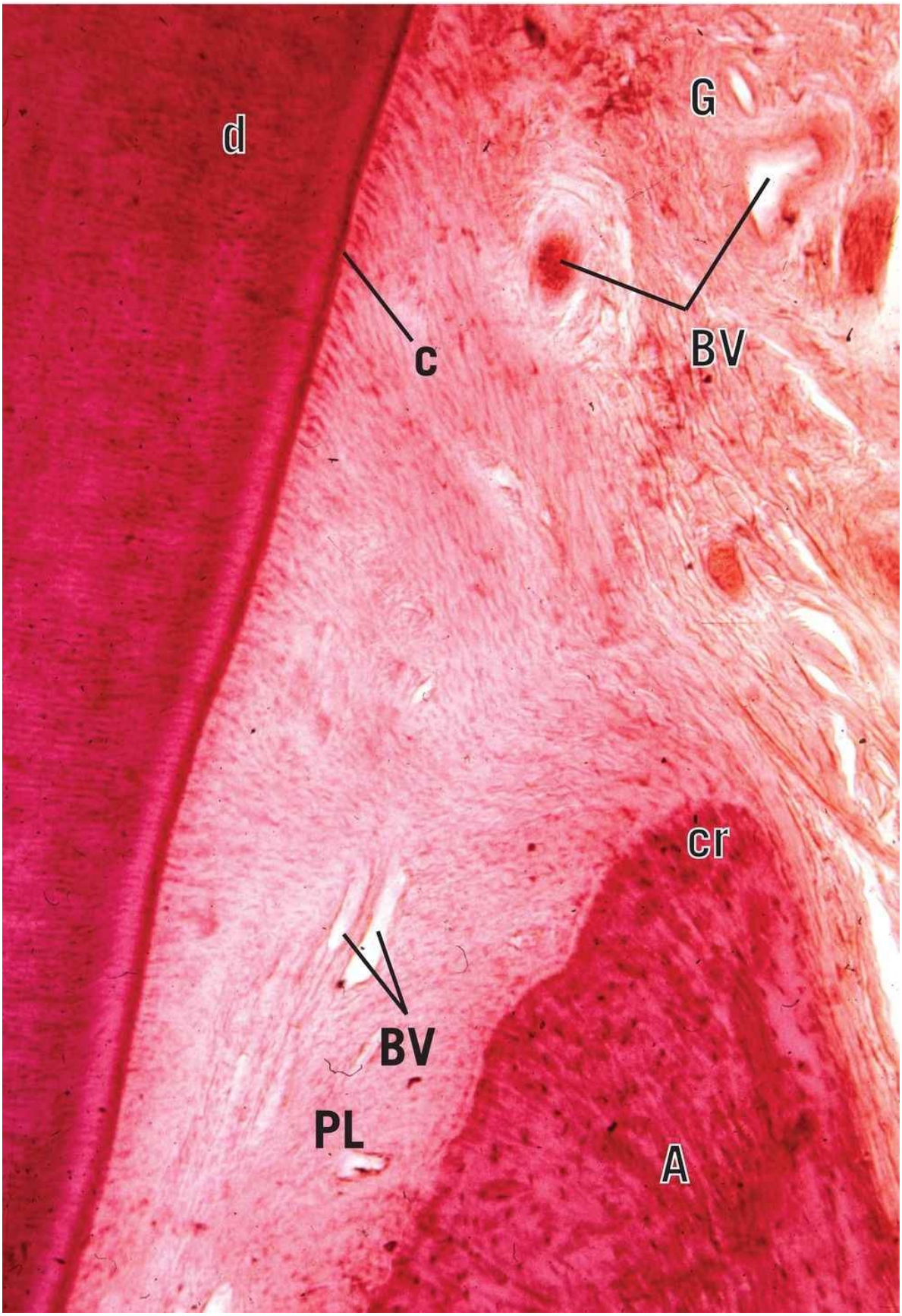
d
G
c
BV
cr
BV
PL
A

FIGURE 2

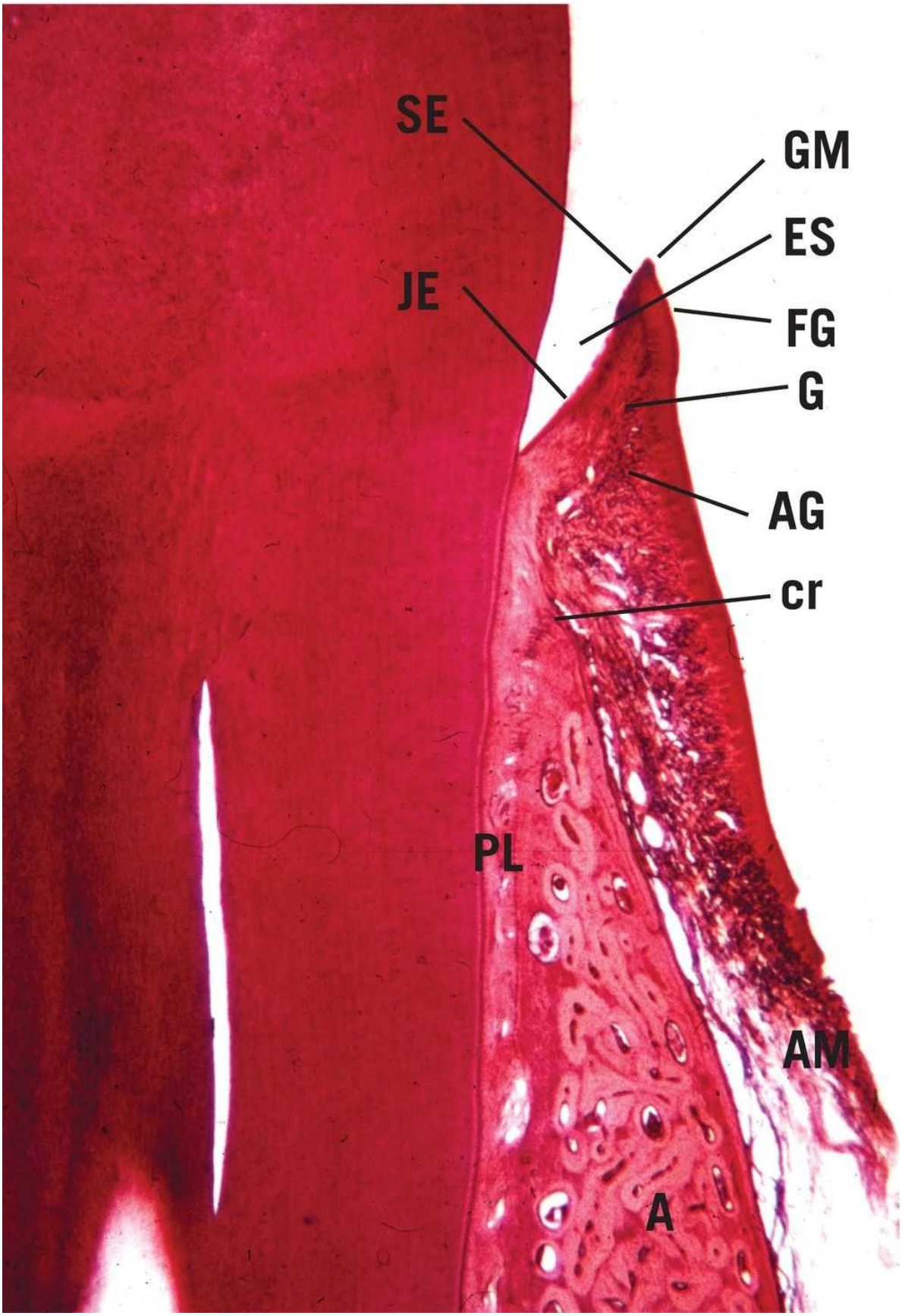
SE
GM
ES
JE
FG
G
AG
cr
PL
AM
A

FIGURE 3

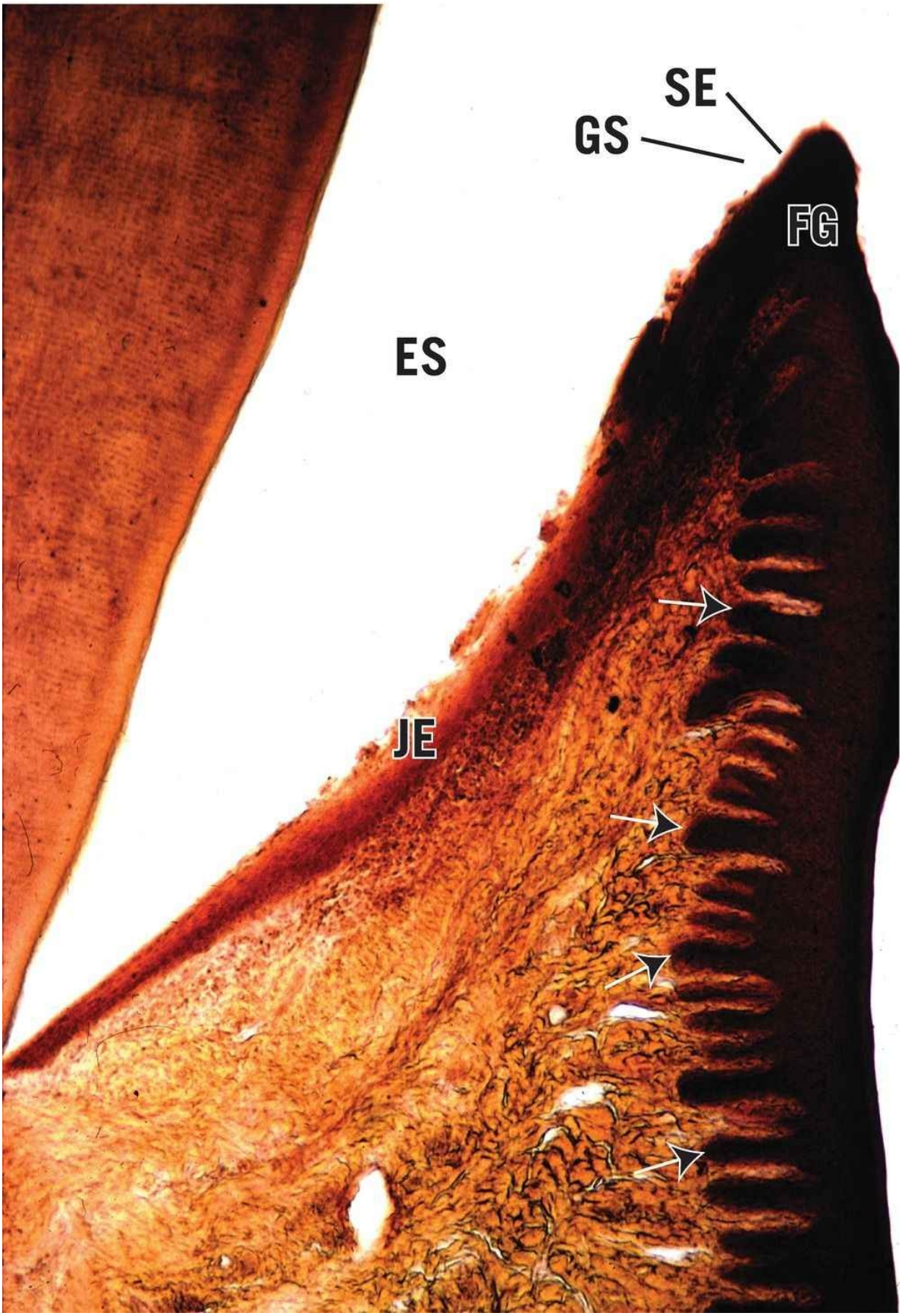
SE
GS
FG
ES
JE

FIGURE 4

PLATE 13-4 Tooth Development

FIGURE 1a Tooth development. Dental lamina. Frontal section. Pig. Paraffin section. ×132.

The dental lamina (DL) is a horseshoe-shaped band of epithelial tissue that arises from the **oral epithelium** (OE) and is surrounded by **mesenchymal cells** (MC). A frontal section of the dental lamina is characterized by the club-shaped appearance in this photomicrograph. The mesenchymal cells in discrete regions at the distal aspect of the dental lamina become rounded and congregate to form the precursor of the dental papilla responsible for the formation of the pulp and dentin of the tooth.

FIGURE 1b Tooth development. Bud stage. Frontal section. Pig. Paraffin section. ×132.

At various discrete locations along the dental lamina (DL), an epithelial thickening, the **bud** (B), makes its appearance. Each bud will provide the cells necessary for enamel formation for a single tooth. The **dental papilla** (DP) forms a crescent-shaped area at the distal aspect of the bud.

FIGURE 2 Tooth development. Cap stage. Frontal section. Pig. Paraffin section. ×132.

Increased mitotic activity transforms the bud into a cap-shaped structure. Observe that three epithelial layers of the enamel organ may be recognized: the outer enamel epithelium (OEE), the **inner enamel epithelium** (IEE), and the intervening **stellate reticulum** (SR). The inner enamel epithelium has begun to enclose the **dental papilla** (DP). Note that mesenchymal cells become elongated, forming the **dental sac** (DS), which will envelop the enamel organ and dental papilla. Moreover, a **bony crypt** (BC) will enclose the dental sac.

FIGURE 3 Tooth development. Bell stage. Frontal section. Pig. Paraffin section. ×132.

As the enamel organ expands in size, it resembles a bell, hence the bell stage of tooth development. This stage is characterized by four cellular layers: **outer enamel epithelium** (OEE), **stellate reticulum** (SR), **inner enamel epithelium** (IEE), and **stratum intermedium** (SI). Observe that the enamel organ is still connected to the **dental lamina** (DL). The **dental papilla** (DP) is composed of rounded mesenchymal cells, whose peripheral-most layer (*arrows*) will differentiate to form odontoblasts. Note the wide basement membrane (*arrowheads*) between the future odontoblasts and inner enamel epithelium (the future ameloblasts). Observe also the spindle-shaped cells of the **dental sac** (DS).

FIGURE 4 Tooth development. Apposition. Frontal section. Pig. Paraffin section. ×132.

The elaboration of dentin (d) and **enamel** (e) is indicative of apposition. Dentin is manufactured by **odontoblasts** (O), the peripheral-most cell layer of the **dental papilla** (DP). The odontoblastic processes (*arrows*) are visible in this photomicrograph as they traverse the **dentin matrix** (DM). **Ameloblasts** (A) are highly elongated, columnar cells that manufacture enamel. The long, epithelial structure located to the left is the **succedaneous lamina** (SL), which is responsible for the development of the permanent tooth.

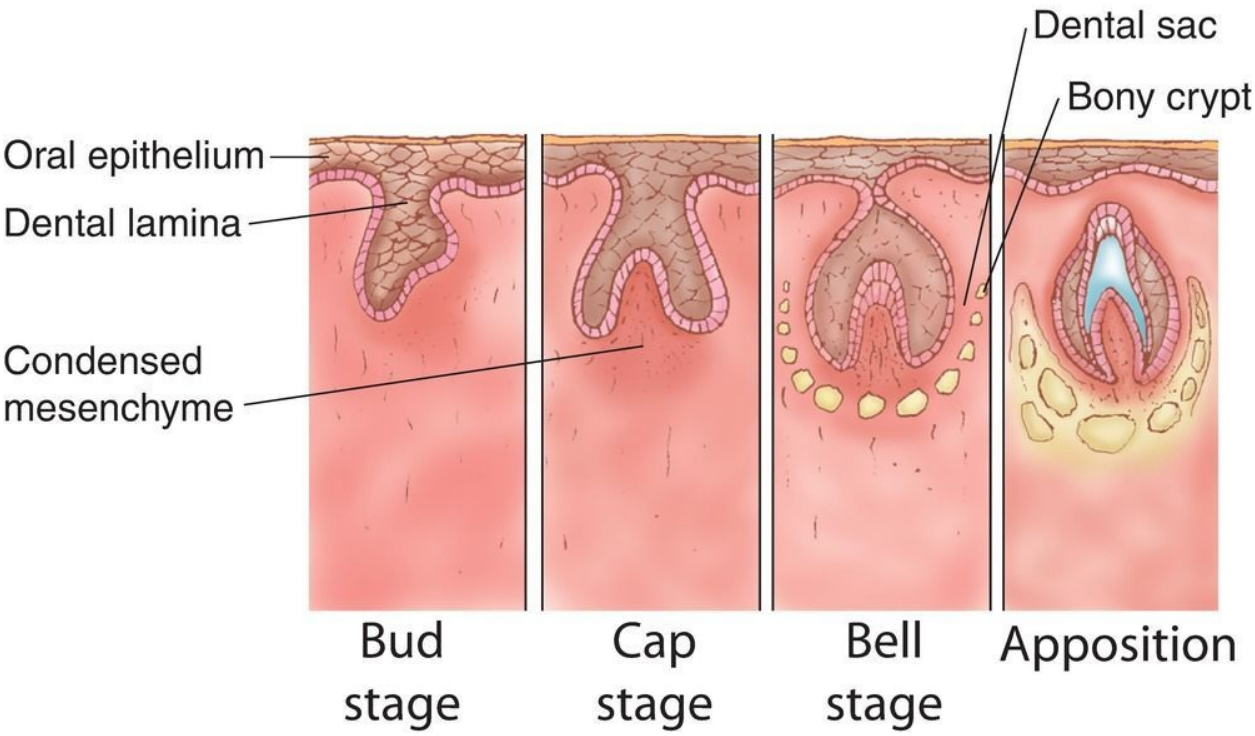

KEY

A	ameloblast	**DP**	dental papilla	**O**	odontoblast
B	bud	**DS**	dental sac	**OE**	oral epithelium
BC	bony crypt	**e**	enamel	**OEE**	outer enamel epithelium
d	dentin	**IEE**	inner enamel epithelium	**SI**	stratum intermedium
DL	dental lamina			**SL**	succedaneous lamina
DM	dentin matrix	**MC**	mesenchymal cell	**SR**	stellate reticulum

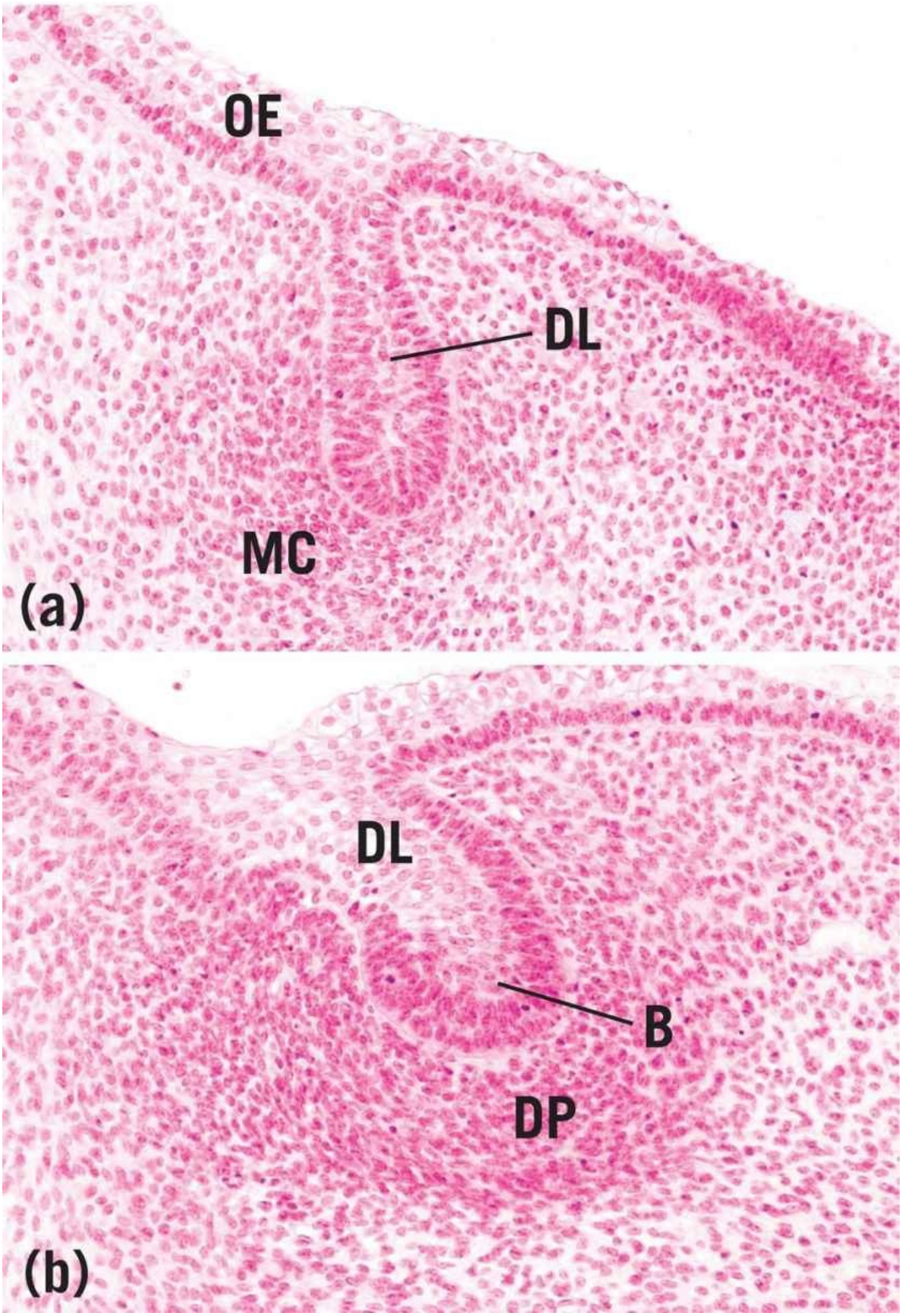
OE
DL
MC
(a)
DL
B
DP
(b)

FIGURE 1

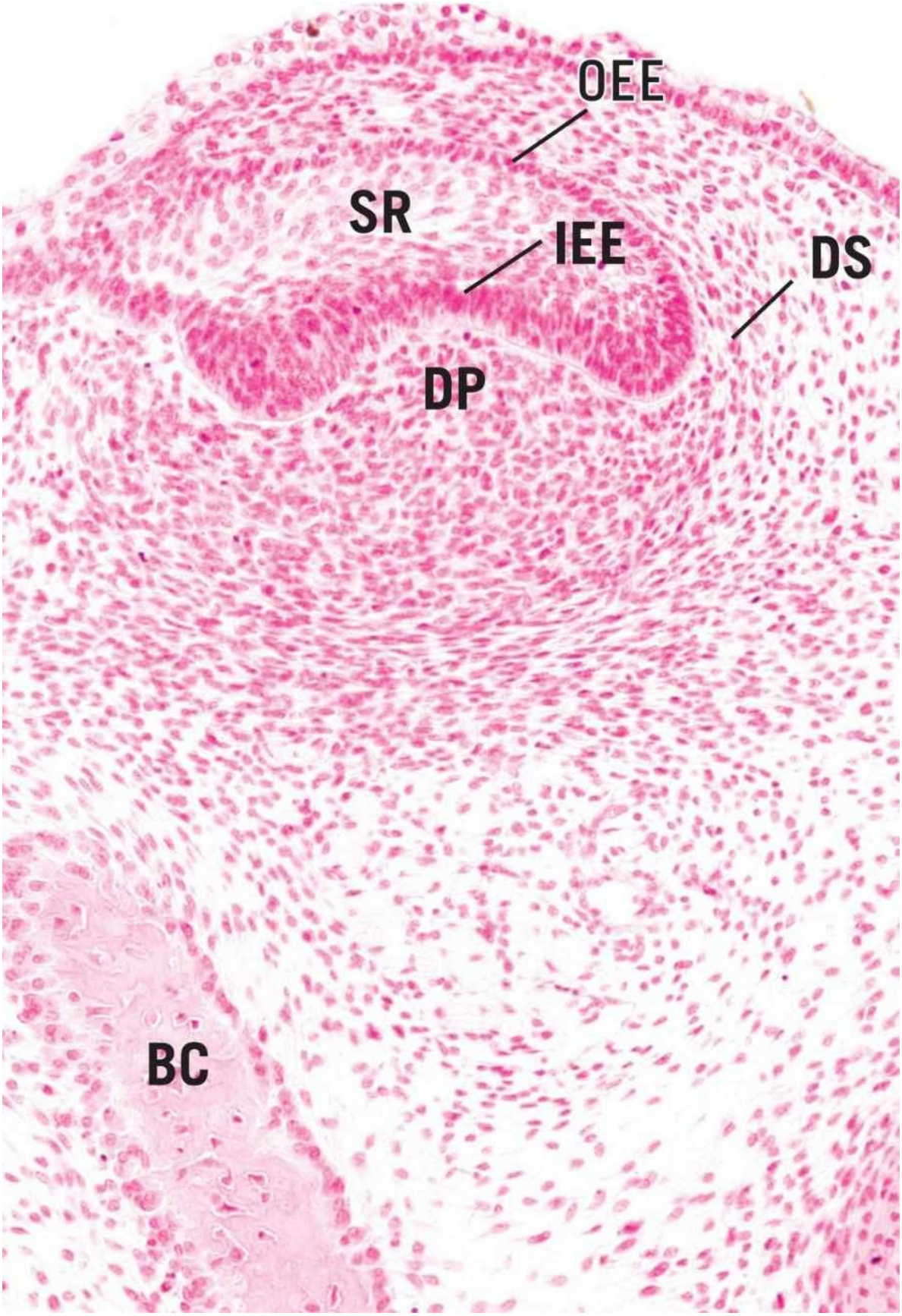
OEE
SR
IEE
DS
DP
BC

FIGURE 2

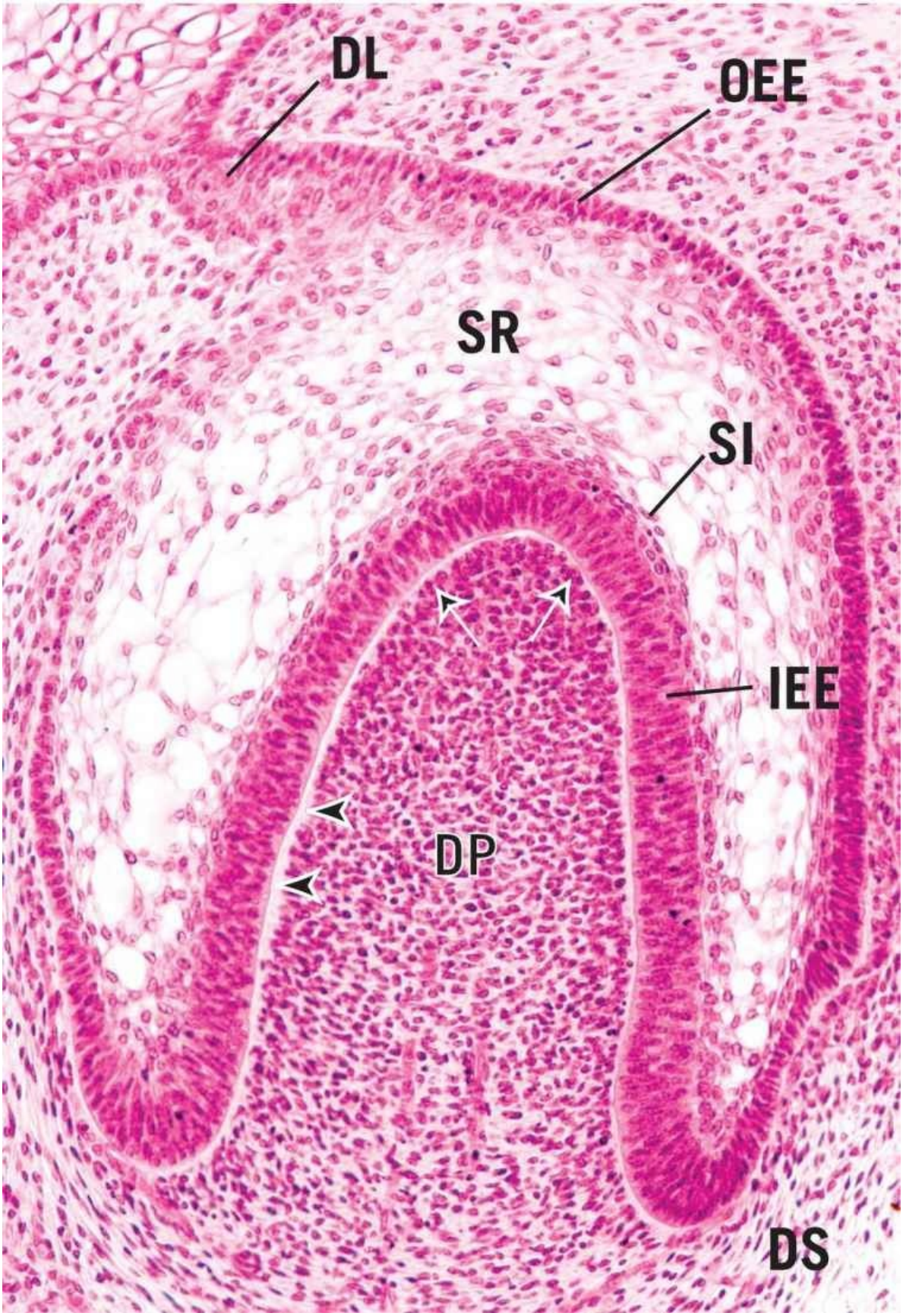
DL
OEE
SR
SI
IEE
DP
DS

FIGURE 3

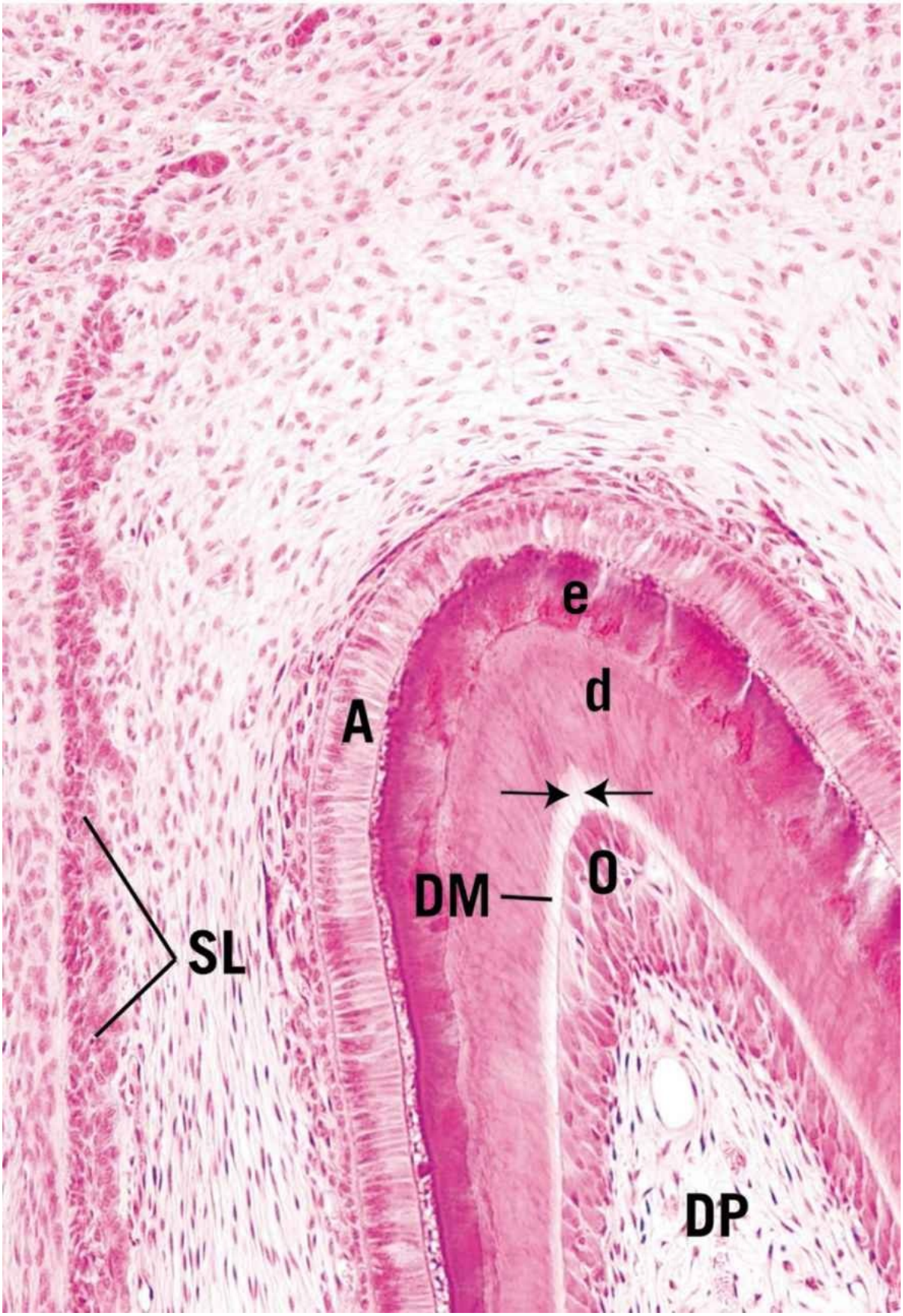
e
d
A
O
DM
SL
DP

FIGURE 4

PLATE 13-5 Tongue

FIGURE 1 Tongue. Human. l.s. Paraffin section. ×20.

Part of the anterior two-thirds of the tongue is presented in this photomicrograph. This muscular organ bears numerous **filiform papillae** (FP) on its dorsal surface, whose stratified squamous epithelium is keratinized (*arrow*). The ventral surface of the tongue is lined by stratified squamous nonkeratinized **epithelium** (Ep). The intrinsic muscles of the tongue are arranged in four layers: **superior longitudinal** (SL), **vertical** (V), **inferior longitudinal** (IL), and horizontal (not shown here). The mucosa of the tongue tightly adheres to the perimysium of the intrinsic tongue muscles by the subepithelial **connective tissue** (CT).

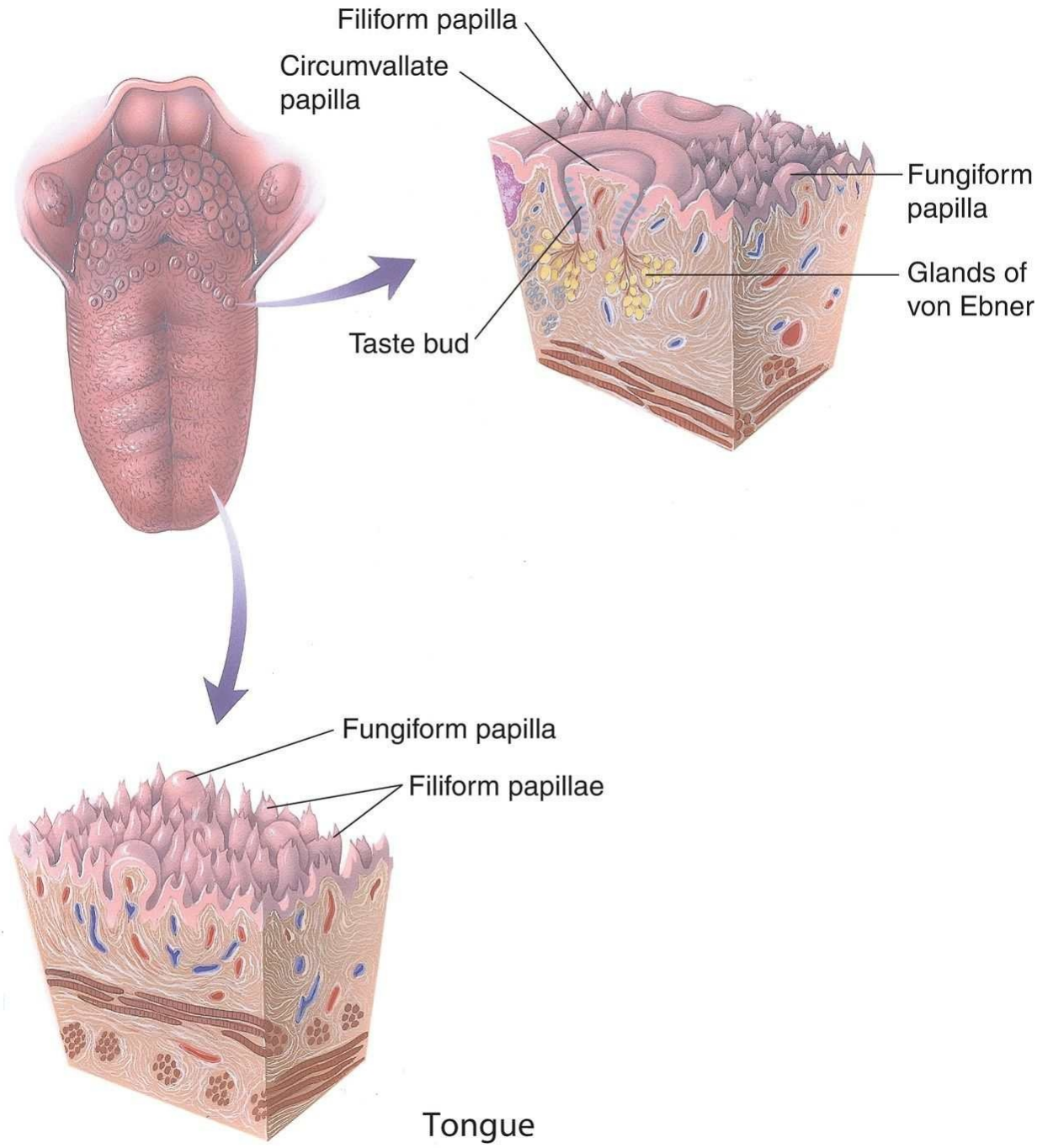

FIGURE 2 Tongue. Human. l.s. Paraffin section. ×14.

The posterior aspect of the anterior two-thirds of the tongue presents circumvallate papillae (Cp). These papillae are surrounded by a deep groove (*arrow*), the base of which accepts a serous secretion via the **ducts** (Du) of the

glands of von Ebner (GE). The **epithelium** (Ep) of the papilla houses taste buds along its lateral aspects but not on its superior surface. The core of the tongue contains **skeletal muscle** (SM) fibers of the extrinsic and intrinsic lingual muscles as well as glands and **adipose tissue** (AT). A region similar to the *boxed area* is presented at a higher magnification in Figure 3.

FIGURE 3 Circumvallate papilla. Monkey. x.s. Plastic section. ×132.

This photomicrograph is a higher magnification of a region similar to the *boxed area* of the previous figure, rotated 90 degrees. Note the presence of the groove (G) separating the **circumvallate papilla** (Cp) from the wall of the groove. **Glands of von Ebner** (GE) deliver a serous secretion into this groove, whose contents are monitored by numerous intraepithelial **taste buds** (TB). Observe that taste buds are not found on the superior surface of the circumvallate papilla, only on its lateral aspect. The connective tissue core of the papilla is richly endowed by **blood vessels** (BV) and **nerves** (N).

KEY

AT	adipose tissue	**FP**	filiform papillae	**SL**	superior longitudinal muscle
BV	blood vessels	**G**	groove	**SM**	skeletal muscle
Cp	circumvallate papillae	**GE**	glands of von Ebner	**TB**	taste buds
CT	connective tissue	**IL**	inferior longitudinal muscle	**V**	vertical muscle
Du	ducts				
Ep	epithelium	**N**	nerves		

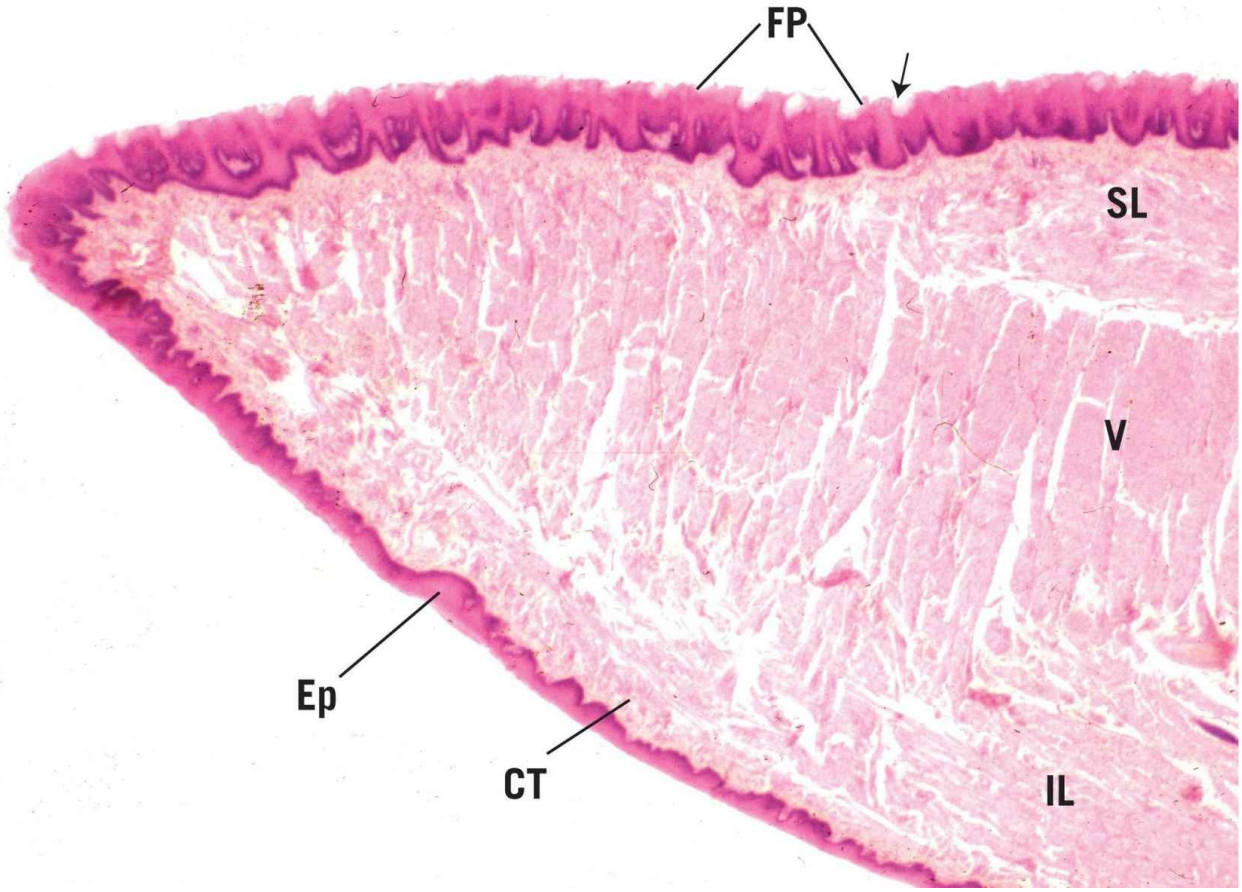

FIGURE 1

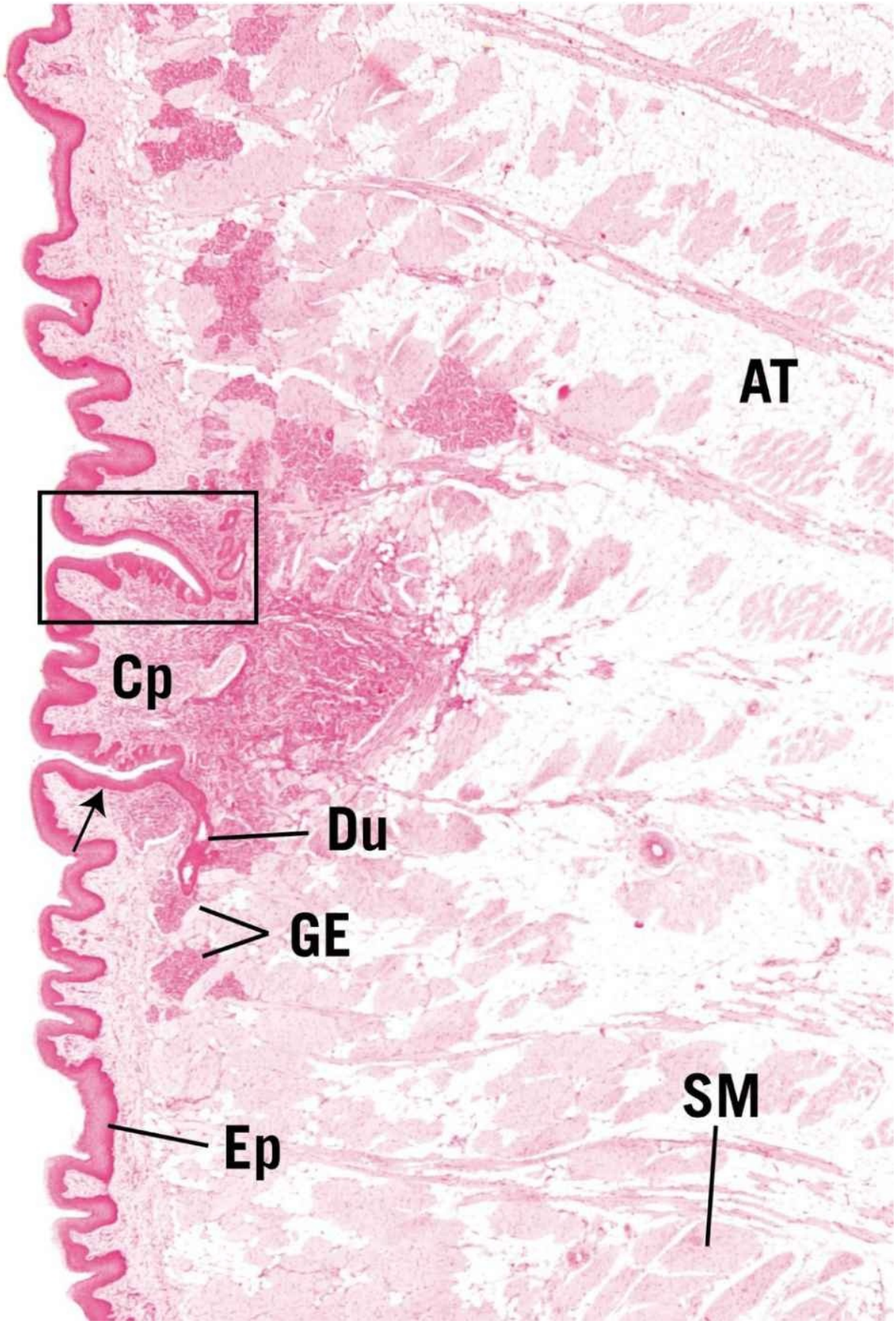
AT
Cp
Du
GE
Ep
SM

FIGURE 2

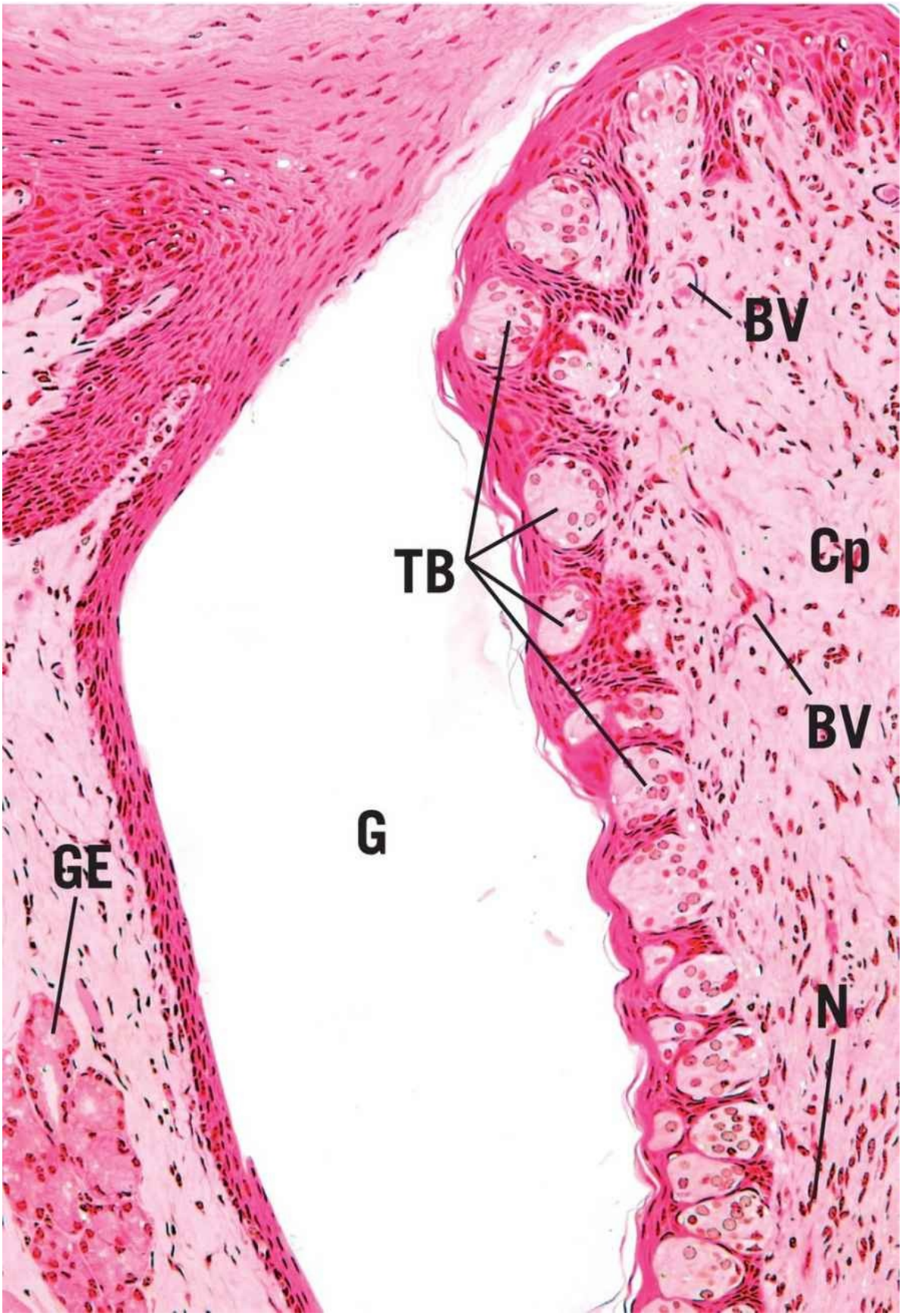
BV
TB
Cp
BV
G
GE
N

FIGURE 3

PLATE 13-6 Tongue and Palate

FIGURE 1 Circumvallate papilla. Monkey. Paraffin section. ×132.

The base of the circumvallate papilla (Cp), the surrounding **groove** (G), and the wall of the groove are evident in this photomicrograph. The **glands of von Ebner** (GE) deliver their serous secretions via short **ducts** (Du) into the base of the groove. Observe the rich **vascular** (BV) and **nerve** (N) supply to this region. Numerous **taste buds** (TB) populate the epithelium of the lateral aspect of the circumvallate papilla. Each taste bud possesses a taste pore (*arrows*) through which taste hairs (microvilli) protrude into the groove. A region similar to the *boxed area* is presented at a higher magnification in Figure 2.

FIGURE 2 Taste bud. Monkey. Paraffin section. ×540.

This is a higher magnification of a region similar to the *boxed area* of Figure 1. Note that the stratified squamous parakeratinized epithelium (Ep) displays squames in the process of desquamation (*arrowheads*). The **taste buds** (TB) are composed of four cell types. **Basal** (lateral) **cells** (BC) are believed to be regenerative in nature, whereas **light cells** (LC), intermediate cells, and **dark cells** (DC) are gustatory. Observe the presence of **blood vessels** (BV) in the subepithelial **connective tissue** (CT).

FIGURE 3 Hard palate. Human. Paraffin section. ×132.

The hard palate possesses a nasal and an oral surface. The stratified squamous parakeratinized epithelium (Ep) of the oral surface forms deep invaginations, **rete ridges** (RR), which interdigitate with the subepithelial **connective tissue** (CT). The thick **collagen fiber bundles** (CF) firmly bind the palatal mucosa to the periosteum of the underlying bone. The hard palate also houses large

deposits of adipose tissue and mucous glands.

FIGURE 4 Soft palate. Human. Paraffin section. ×132.

The oral surface of the soft palate is lined by a stratified squamous nonkeratinized epithelium (Ep), which interdigitates with the **lamina propria** (LP) by the formation of shallow **rete ridges** (RR). The soft palate is a moveable structure, as attested by the presence of **skeletal muscle fibers** (SM). The core of the soft palate also houses numerous **mucous glands** (MG) that deliver their secretory products into the oral cavity via short, straight ducts.

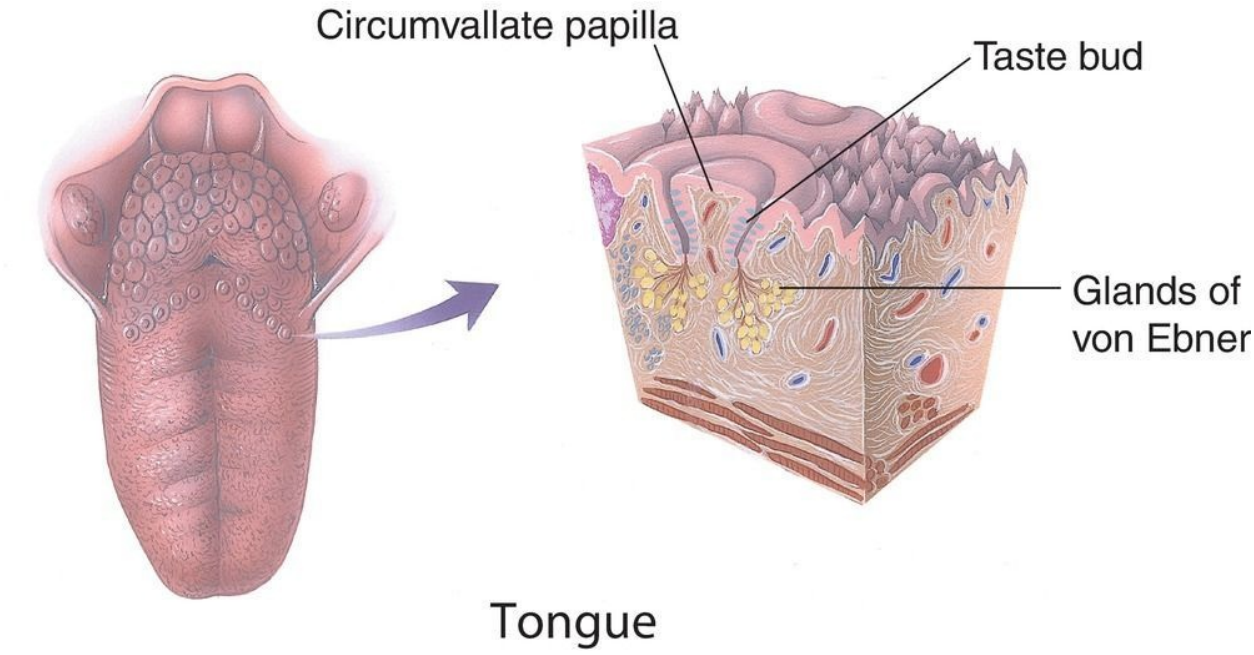

KEY

BC	basal cells	**Du**	ducts	**MG**	mucous glands
BV	blood vessels	**Ep**	epithelium	**N**	nerve
CF	collagen fiber bundles	**G**	groove	**RR**	rete ridges
Cp	circumvallate papilla	**GE**	glands of von Ebner	**SM**	skeletal muscle
CT	connective tissue	**LC**	light cells	**TB**	taste buds
DC	dark cells	**LP**	lamina propria		

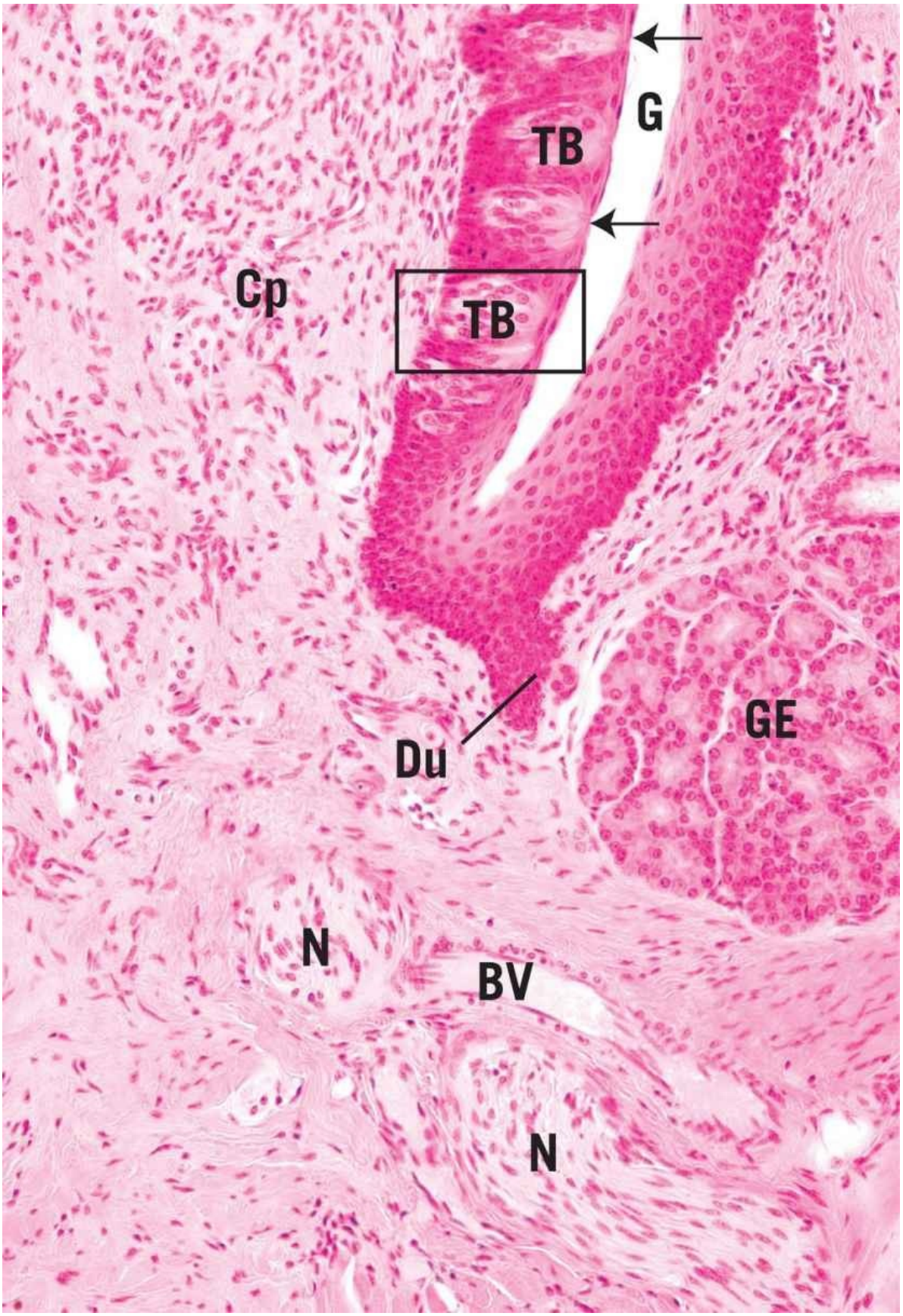
G
TB
Cp
TB
Du
GE
N
BV
N

FIGURE 1

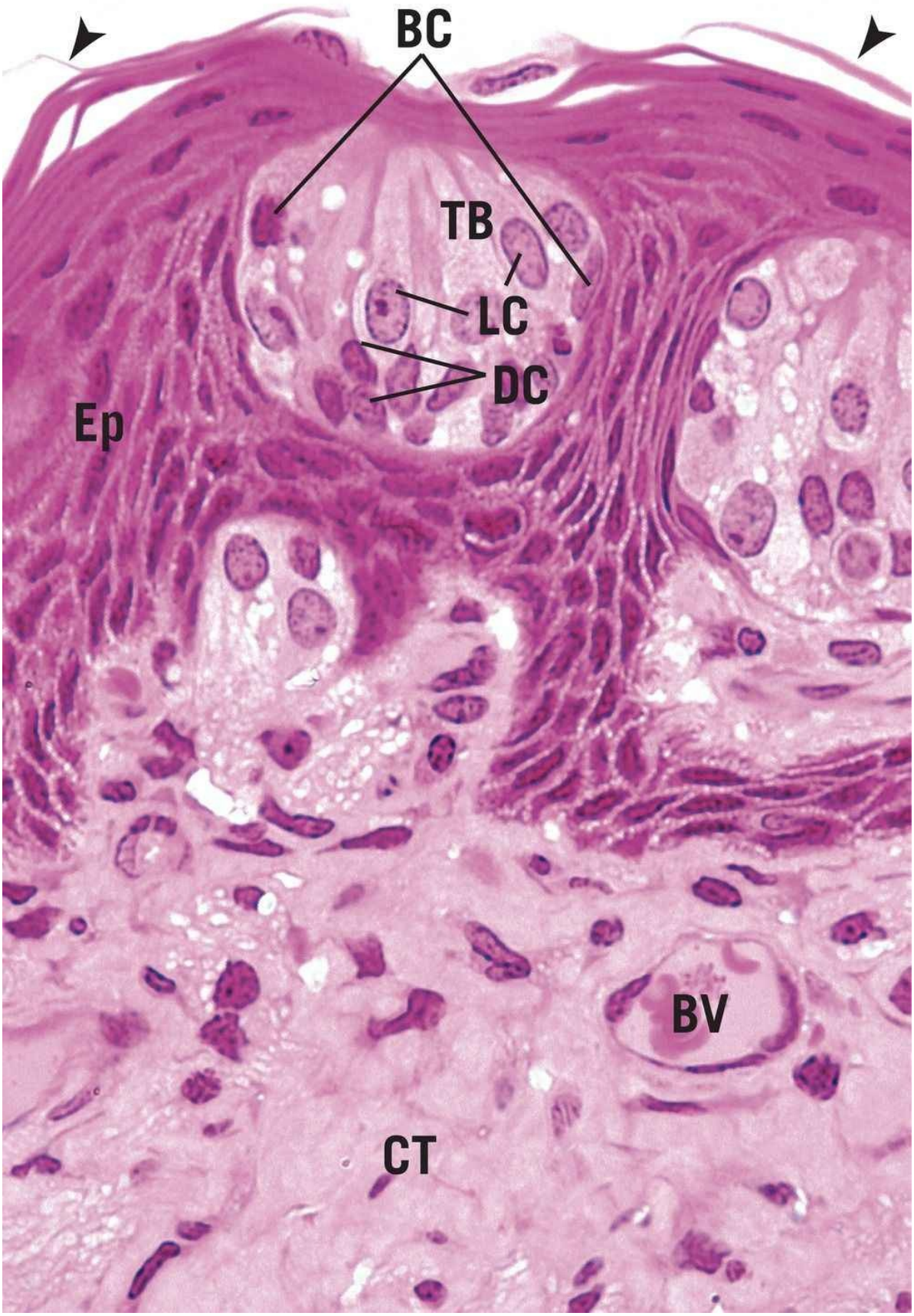
BC
TB
LC
DC
Ep
BV
CT

FIGURE 2

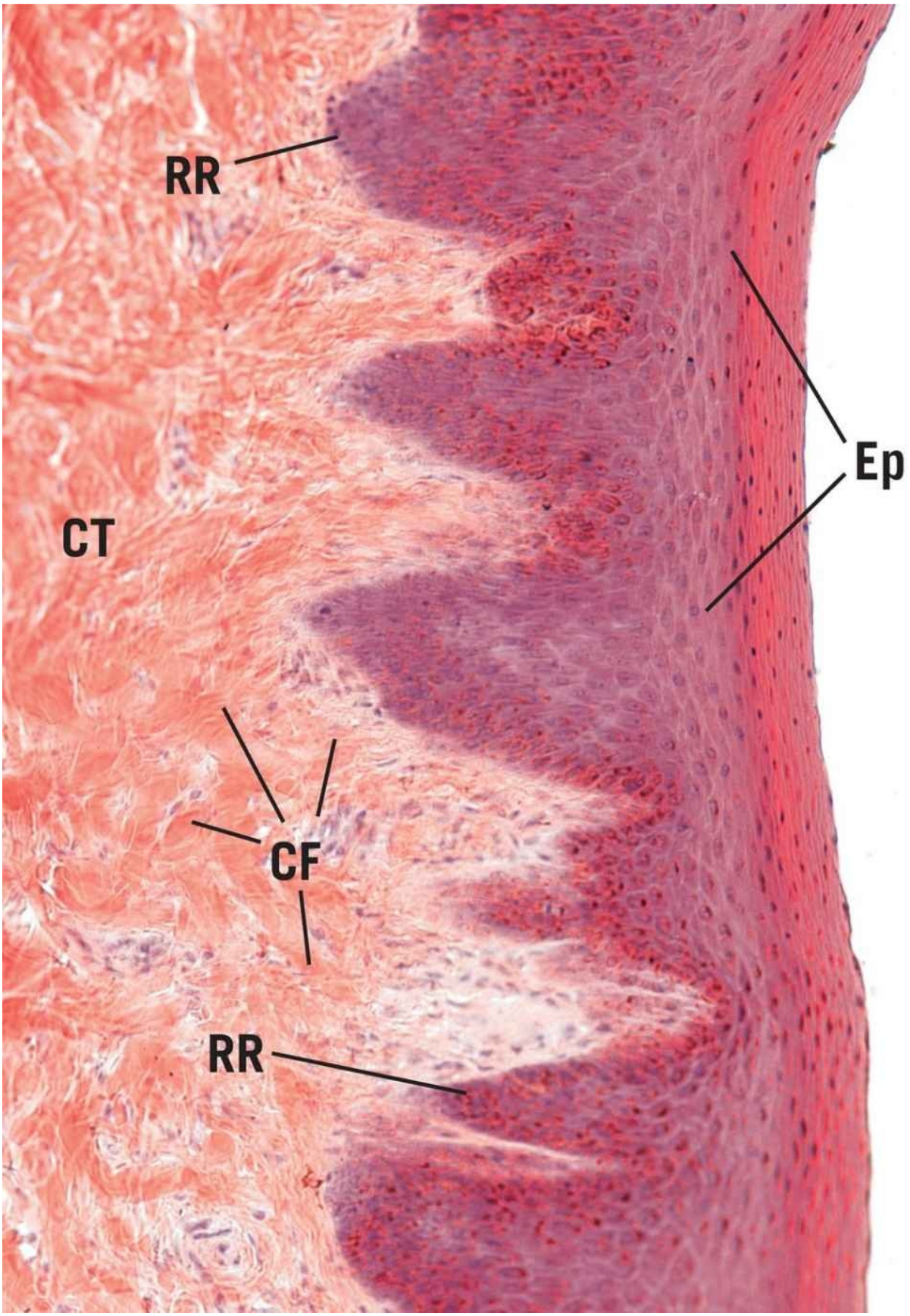
RR
Ep
CT
CF
RR

FIGURE 3

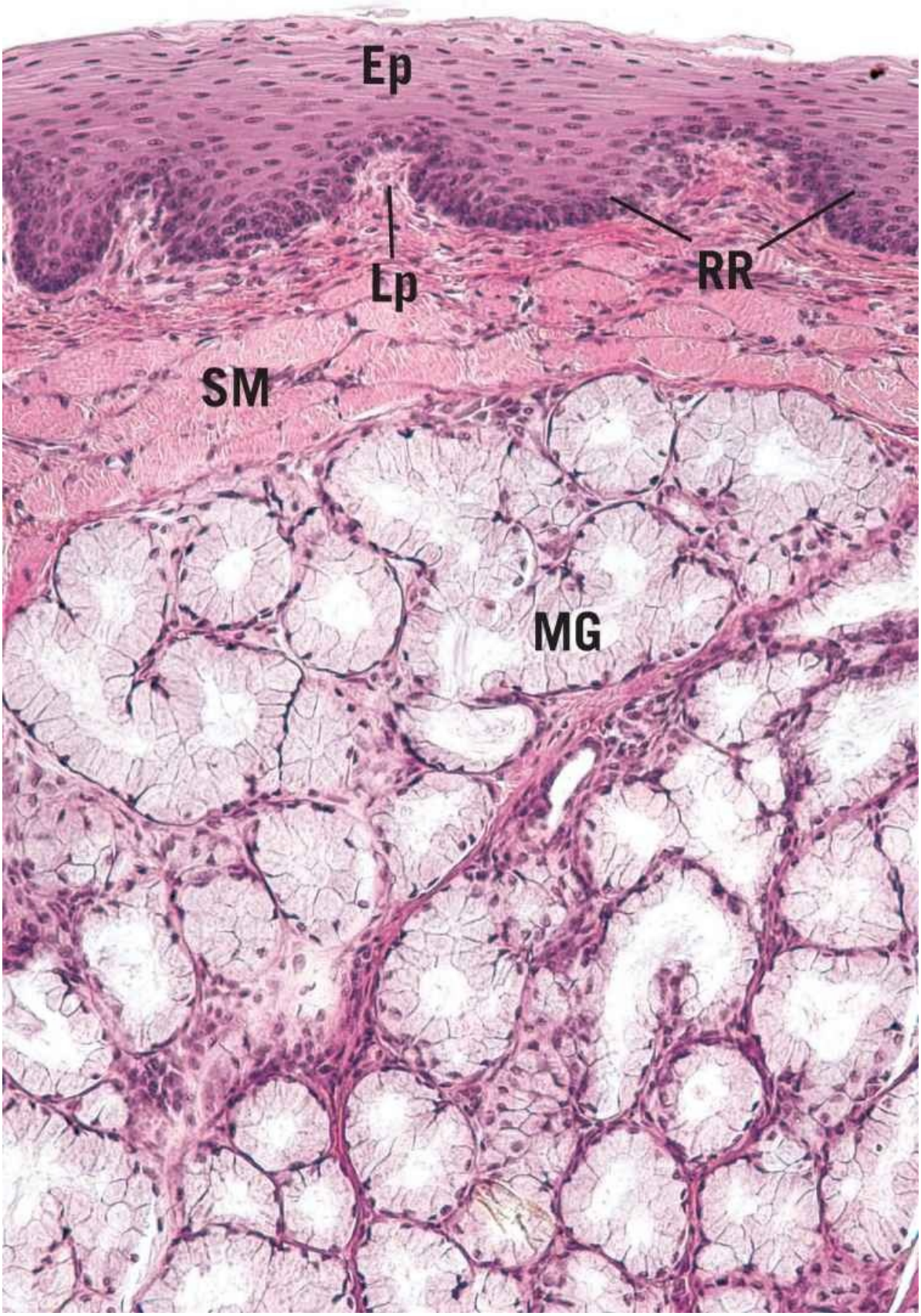
Ep
Lp
RR
SM
MG

FIGURE 4

PLATE 13-7 Teeth and Nasal Aspect of the Hard Palate

FIGURE 1 Human central incisor roots. Paraffin section. ×132.

The roots of two human central incisors and their supporting tissues are noted in this composite photomicrograph. Note that the root of one incisor, Root 1, is at the top of the figure, and progressing down the page, the **hyaline layer of Hopewell-Smith** (HL) separates the **dentin** (d) of the root from the **cementum** (c). The **periodontal ligament** (PL1), with its attendant **blood vessels** (BV), of this tooth suspends tooth 1 in its alveolus. The **interdental septum** (IS), positioned between the two incisors and composed of woven bone, is formed by the fusion of the **alveolar bones proper** (ABP 1 and 2) of each root. Note the presence of **osteons** (Os) in the woven bone; the center of these osteons approximates the line of fusion between the two alveolar bones proper. The **periodontal ligament** of the other incisor (PL 2) is located between the alveolar bone proper (ABP 2) and the **cementum** of this tooth. Its **dentin** (d) and **hyaline layer of Hopewell-Smith** (HL) of root 2 are evident.

FIGURE 2 Hard palate. Human. Paraffin section. ×132.

The hard palate possesses a nasal and an oral surface. Note that the pseudostratified ciliated columnar **epithelium** (Ep) displays cilia and an **intraepithelial gland** (IeGL). Observe the presence of **glands** (Gl) and **blood vessels** (BV) in the subepithelial **connective tissue** (CT).The epithelium and the subepithelial connective tissue are collectively referred to as the **mucoperiosteum** (MP), which is firmly attached to the **bony shelf** (B) of the palate. A higher magnification of the *boxed area* is presented in Figure 3.

FIGURE 3 Hard palate. Human. Paraffin section. ×270.

This is a higher magnification of a region similar to the *boxed area* of Figure 2.

Note the presence of **glands** (Gl), **blood vessels** (BV), and **lymph vessels** (L) within the subepithelial **connective tissue** (CT). The thick collagen fiber bundles firmly bind the palatal mucosa to the periosteum of the underlying bone. Observe the clearly visible **cilia** (c) of the pseudostratified ciliated columnar **epithelium** (Ep) covering the nasal surface of the hard palate.

KEY

ABP	alveolar bone proper	**Ep**	epithelium	**IS**	interdental septum
B	bony shelf	**Gl**	gland	**L**	lymph vessel
BV	blood vessel	**HL**	hyaline layer of Hopewell-Smith	**MP**	palatal mucosa
C	cementum			**Os**	osteon
CT	connective tissue	**IeGL**	intraepithelial gland	**PL**	periodontal ligament
d	dentin				

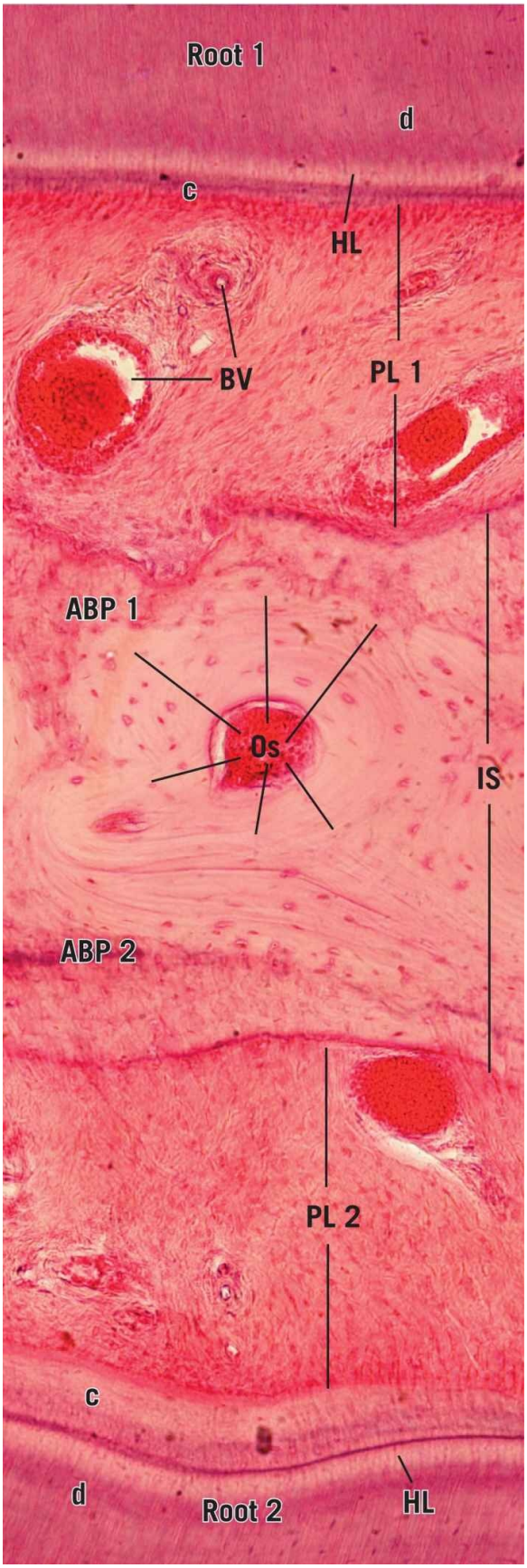
Root 1
d
c
HL
BV
PL 1
ABP 1
Os
IS
ABP 2
PL 2
c
d
Root 2
HL

FIGURE 1

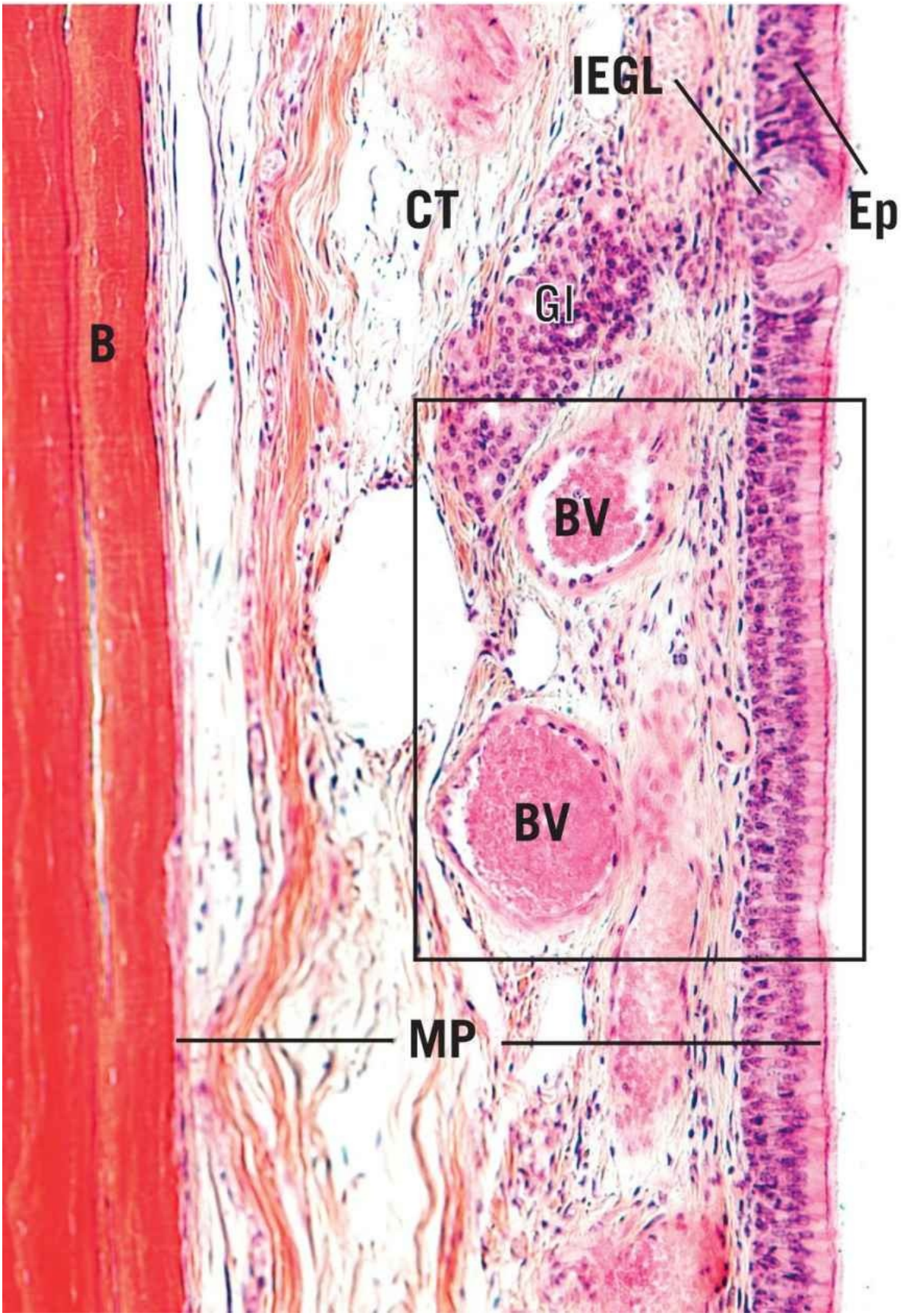
IEGL
Ep
CT
Gl
B
BV
BV
MP

FIGURE 2

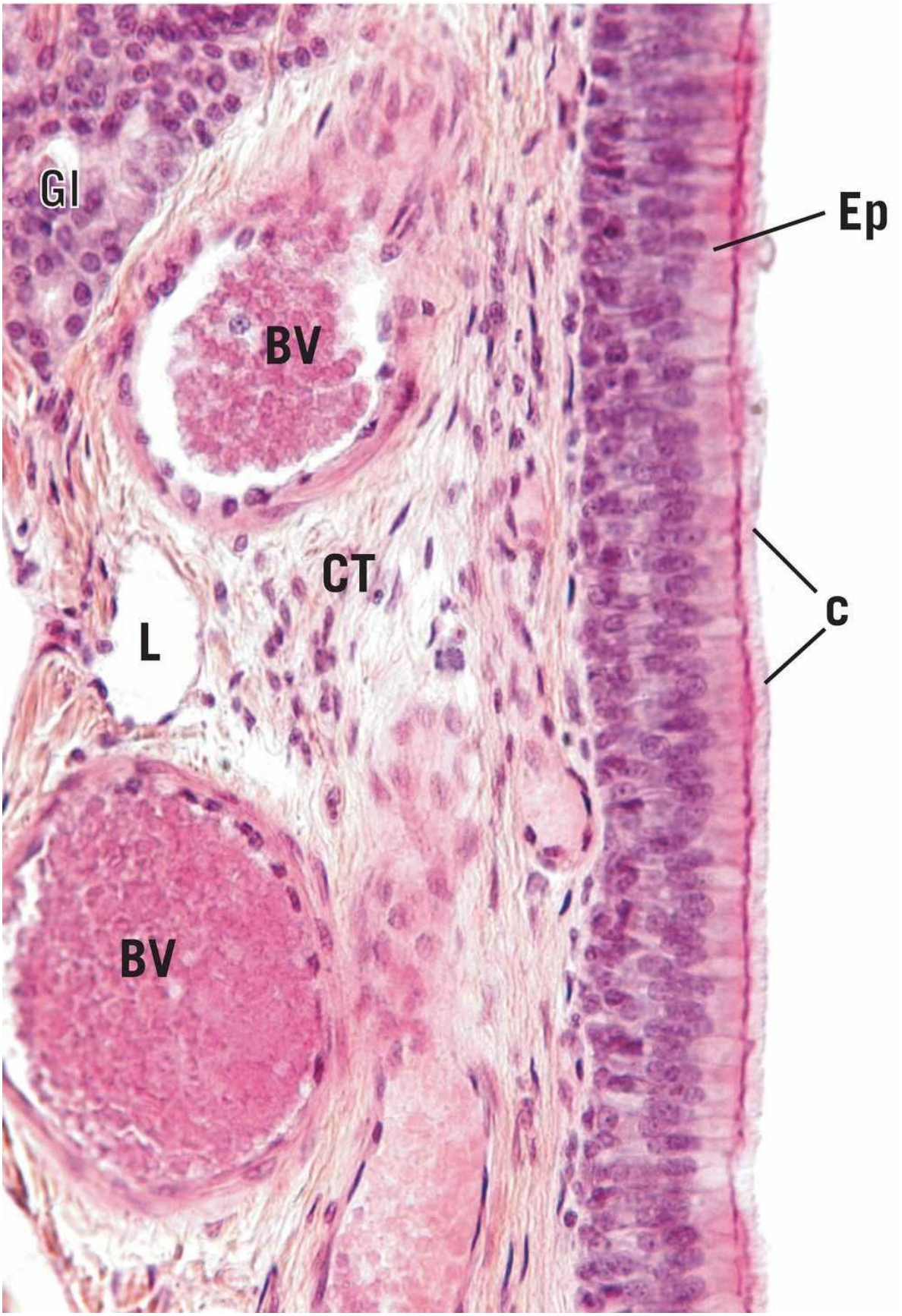
Gl
Ep
BV
CT
L
C
BV

FIGURE 3

PLATE 13-8 Teeth Scanning Electron Micrograph of Enamel

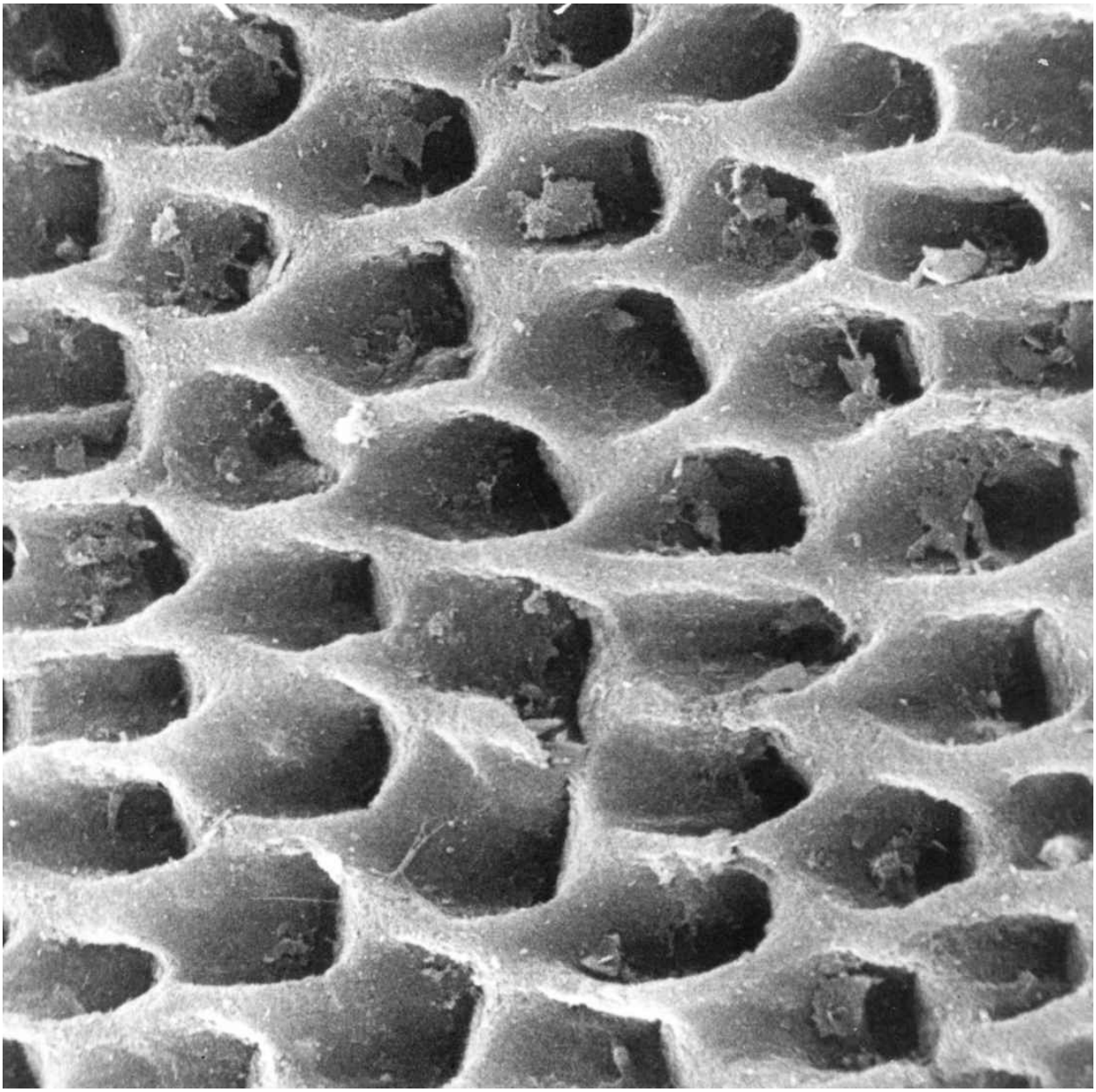

FIGURE 1

FIGURE 1 Human enamel. Scanning electron microscopy. ×3,150.

This three-dimensional view of the forming mineralized human enamel displays rod spaces (the recesses) surrounded by the interrod enamel. The rod spaces were occupied by Tomes' processes of the ameloblasts, and, as the ameloblasts recede, rod spaces are filled in by the secretory mechanism and the spaces are

filled by enamel known as rod segments. The arched aspects of the rod spaces are directed occlusally. As rod segments are positioned on top of each other, they form an enamel rod whose shape resembles a keyhole. (From Fejerskov O. Human dentition and experimental animals. J Dent Res 1979;58(Special Issue B):725–734.)

PLATE 13-9 Teeth Scanning Electron Micrograph of Dentin

FIGURE 1

FIGURE 1 Human dentin. Scanning electron microscopy. ×3,800.

This three-dimensional view of mineralized human dentin displays a longitudinal section of dentinal tubules. In a healthy, living dentin, the tubules house the processes of odontoblasts that extend at least 1 mm into the dentinal tubule. Additionally, some of the tubules also house nerve fibers, and all of the tubules are filled completely with an extracellular fluid that originates in the pulp of the tooth. (From Thomas H. The dentin-predentin complex and its permeability: anatomical overview. J Dent Res 1985;64(Special Issue B):607–612.)

Selected Review of Histologic Images

REVIEW PLATE 13-1

FIGURE 1 Lip. Human l.s. Paraffin section. ×14.

This is a low-magnification photomicrograph of the human lip showing that its **core** of skeletal muscle and some connective tissue is covered by a stratified squamous epithelium whose structure determines the three aspects of the lip. The internal, or **mucosal aspect**, is a wet epithelium that is not cornified. The subepithelial connective tissue houses **minor mucous salivary glands** (MSG). The middle aspect of the lip—where the lipstick is placed—is the **vermilion zone** (VZ), devoid of hair follicles but is keratinized. Its rete apparatus is highly convoluted, permitting capillary loops to reach near the surface, imparting a pink coloration to this region. The external, or **skin aspect**, is a thin skin displaying

hair follicles (H). (Reprinted from Leslie P. Gartner. Oral Histology and Embryology, 3rd ed. Baltimore: Jen House Publishing Company, 2014, with permission.)

FIGURE 2 Tongue tip. Human l.s. Paraffin section. ×14.

This is a low magnification of the tip of a human tongue showing that its core is composed of skeletal muscle fibers, arranged in four different orientations, **superior longitudinal** (SL), **vertical** (Ve), **inferior longitudinal** (IL), and horizontal (not shown). The epithelial covering of the tongue is stratified squamous. It is keratinized on its **dorsal surface** (D) and nonkeratinized on its **ventral surface** (V). The dorsal surface of the tongue presents with lingual papillae, two types of which are visible in this photomicrograph, the highly keratinized and most numerous **filiform papillae** (*arrow*), and the mushroom-shaped **fungiform papillae** (F). (Reprinted from Leslie P. Gartner. Oral Histology and Embryology, 3rd ed. Baltimore: Jen House Publishing Company, 2014, with permission.)

FIGURE 3 Tongue tip. Human l.s. Paraffin section. ×14.

This is a low-magnification photomicrograph of a **circumvallate papilla** from a human tongue. Note that the subepithelial connective tissue of this region of the dorsal tongue surface has **glands of von Ebner** whose **ducts** deliver their serous secretion into the **groove** that surrounds the circumvallate papilla. Observe that the wall of the circumvallate papilla is rich in **taste buds** (TB). (Reprinted from Leslie P. Gartner. Oral Histology and Embryology, 3rd ed. Baltimore: Jen House Publishing Company, 2014, with permission.)

FIGURE 4 Tongue tip. Human l.s. Paraffin section. ×540.

This photomicrograph presents four taste buds located on the wall of the circumvallate papilla in the previous figure. Note that the orientation of this photomicrograph is perpendicular to that of Figure 3. The classical description, as viewed with the light microscope, describes three types of cells, short **basal cells** (BC), lightly staining **sustentacular cells** (SC), and dark **neuroepithelial**

cells (NE). Observe the **taste pores** (TP) that open into the groove surrounding the circumvallate papilla. (Reprinted from Leslie P. Gartner. Oral Histology and Embryology, 3rd ed. Baltimore: Jen House Publishing Company, 2014, with permission.)

KEY

BC	basal cell	**MSG**	minor mucous salivary gland	**TB**	taste bud
D	dorsal surface			**TP**	taste pore
F	fungiform papillae	**NE**	neuroepithelial cell	**V**	ventral surface
H	hair follicle	**SC**	sustentacular cell	**Ve**	vertical
IL	inferior longitudinal	**SL**	superior longitudinal	**VZ**	vermilion zone

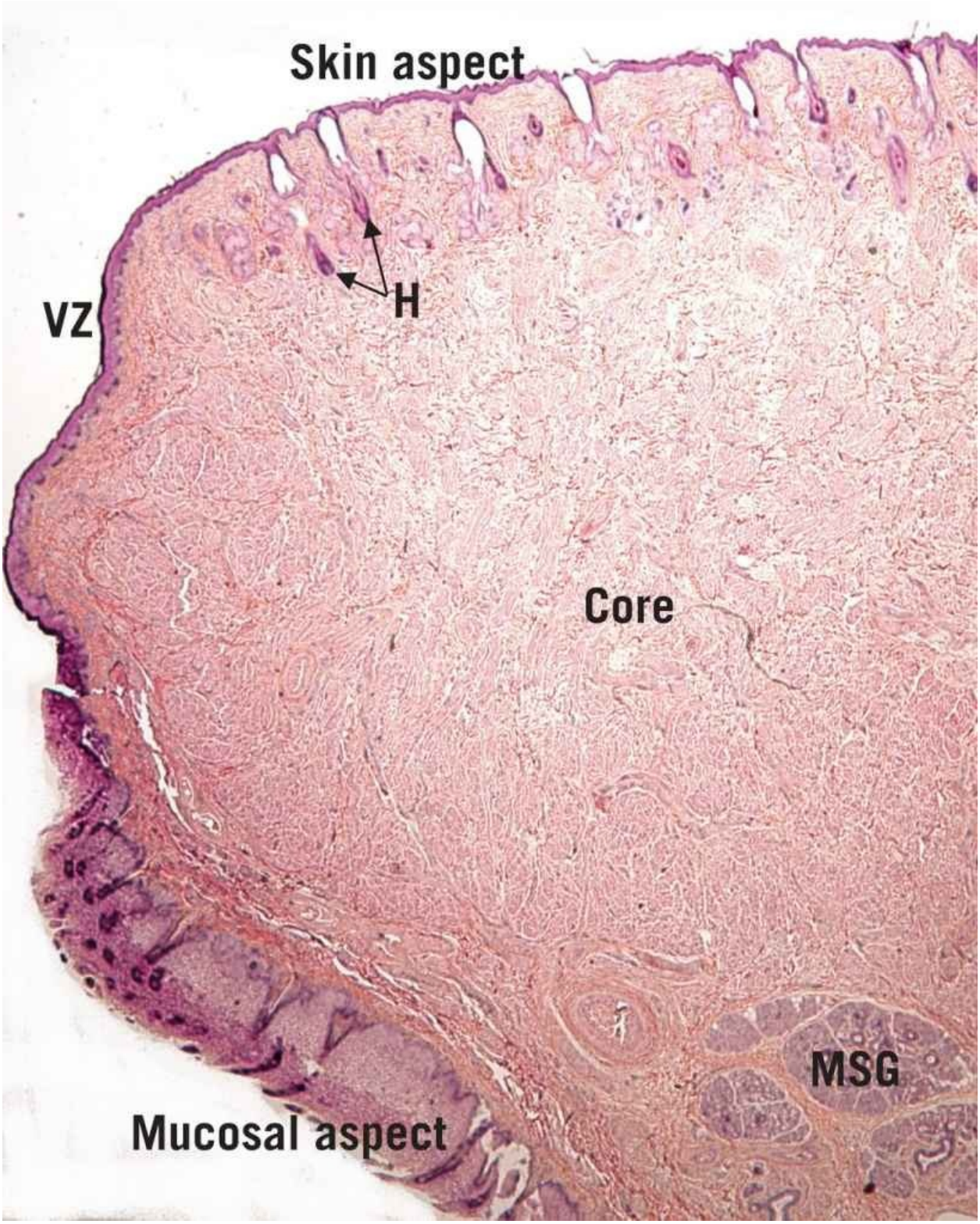

FIGURE 1

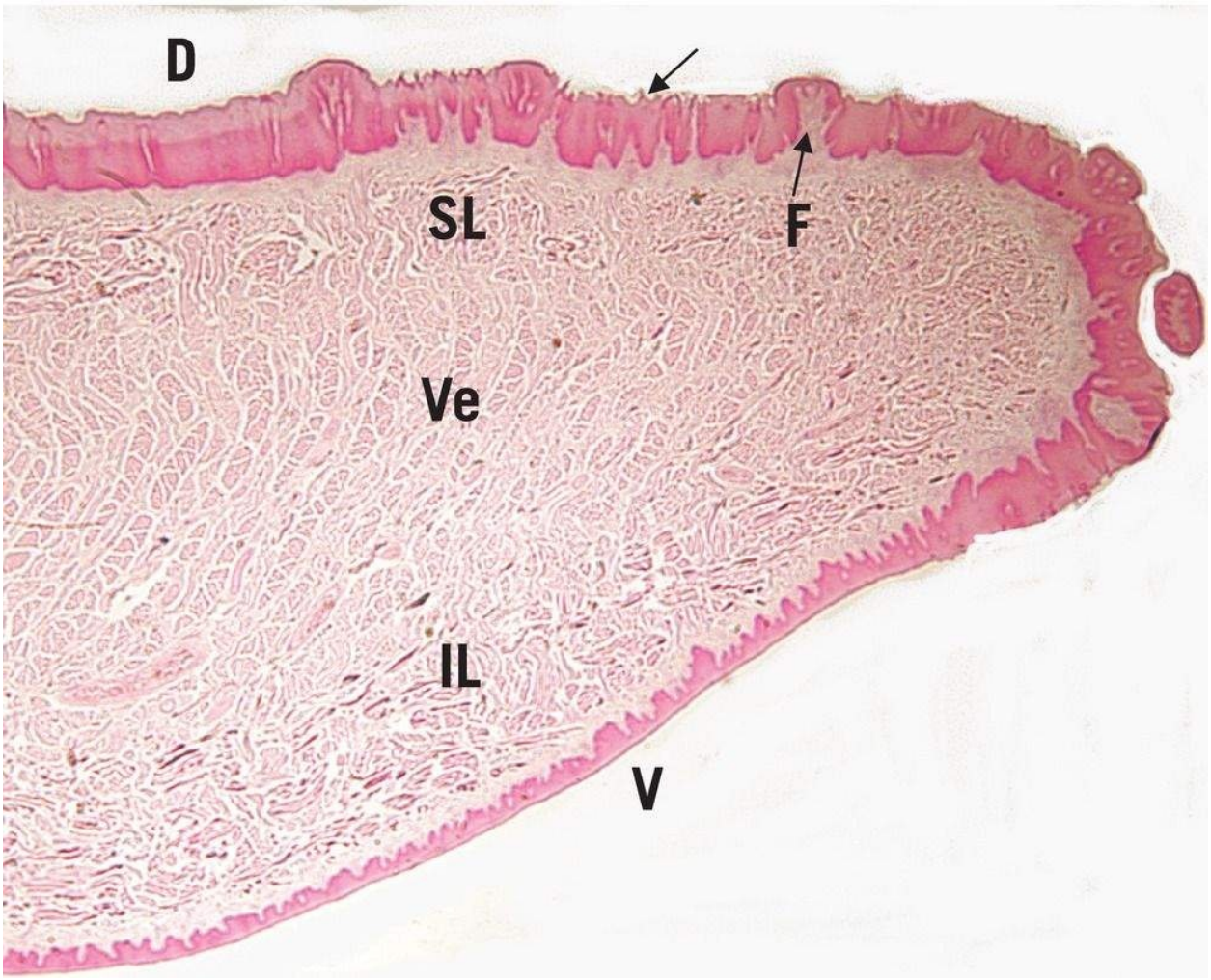

FIGURE 2

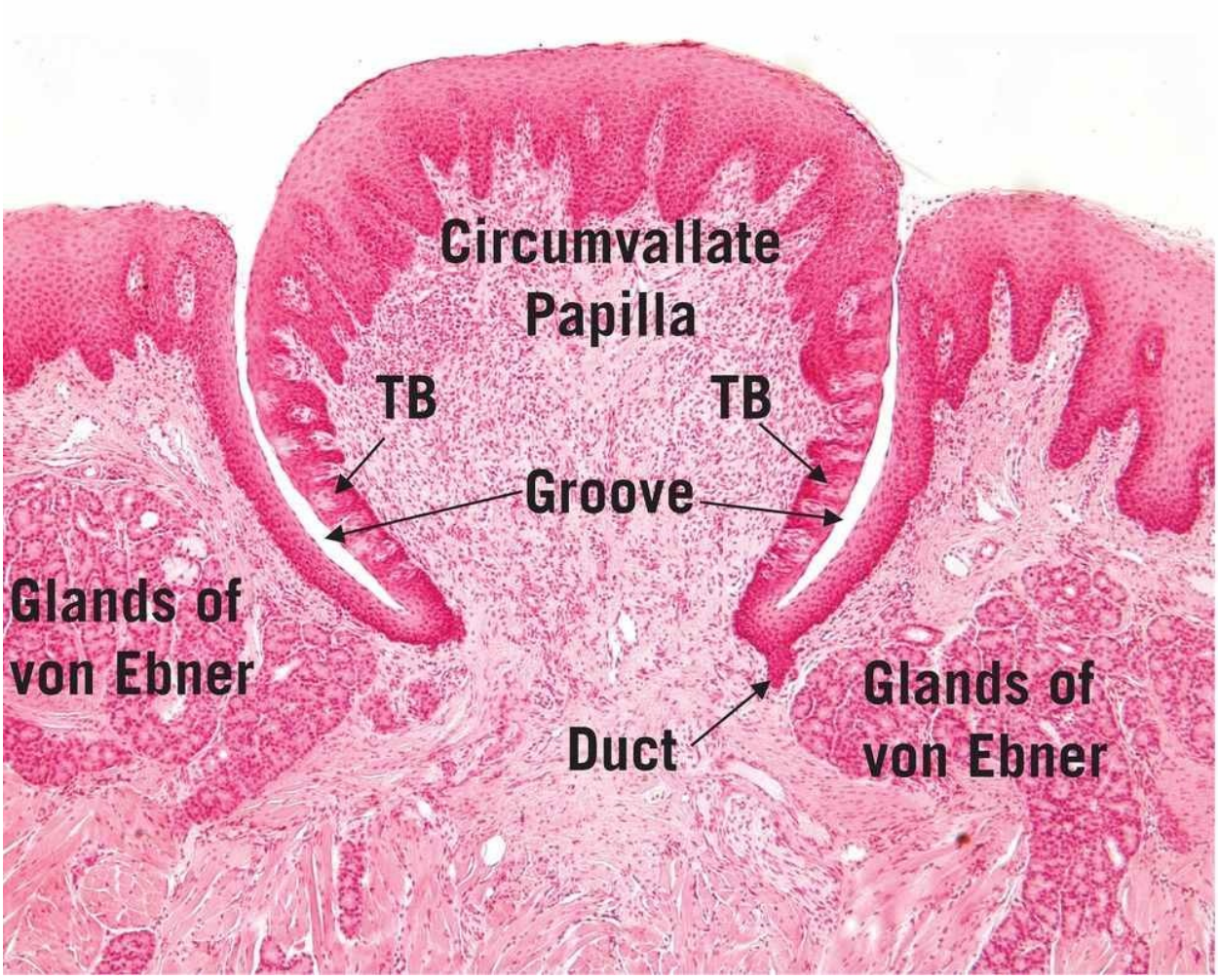
Circumvallate
Papilla
TB
TB
Groove
Glands of
von Ebner
Duct
Glands of
von Ebner

FIGURE 3

FIGURE 4

REVIEW PLATE 13-2

FIGURE 1 Adjoining first and second molar teeth. Human l.s. Paraffin section. ×14.

The two **molars** (tooth 1 and tooth 2) are separated from each other by a bony **interdental septum** (IDS) whose region that surrounds the root of each tooth is known as the **alveolar bone proper** (ABP). The gingival tissue between the two teeth has a depression in its apex, known as the **col**. The two molars are secured to each other via a gingival ligament, known as the **transseptal fiber group** (TS). The **dentin** and **cementum** (C) of the teeth are readily visible, but the

enamel has been removed during the decalcification process. Observe the **furcation** (F) of tooth 1. (Reprinted from Leslie P. Gartner. Oral Histology and Embryology, 3rd ed. Baltimore: Jen House Publishing Company, 2014, with permission.)

FIGURE 2 Incisor tooth. Human l.s. Paraffin section. ×14.

This low-magnification photomicrograph of a human incisor tooth and its adjacent gingiva displays the **dentin** of the tooth and the empty space (**enamel space**) occupied by the enamel prior to its removal during the decalcification of the specimen. The gingiva, whose **margin** (GM) dips into the depression, is known as the sulcus between the enamel and the soft tissue. The **sulcular epithelium** (SE) is continuous with the **junctional epithelium** (JE). On the oral aspect, the gingiva is separated into the **free gingiva** (FG) and the **attached gingiva** (AG). The attached gingiva has a great deal of frictional forces acting on it; therefore, its **rete apparatus** (RA) is highly developed. The **crest of the alveolus** is clearly evident. The **alveolar crest fibers** (ACF) of the periodontal ligament attach to the cementum of the root and to the crest of the alveolus. The **dentogingival** (DGF) and **dentoperiosteal fibers** (DPF) of the gingiva are also evident. (Reprinted from Leslie P. Gartner. Oral Histology and Embryology, 3rd ed. Baltimore: Jen House Publishing Company, 2014, with permission.)

KEY

ABP	alveolar bone proper	**F**	furcation	**RA**	rete apparatus
ACF	alveolar crest fiber	**FG**	free gingiva	**SE**	sulcular epithelium
AG	attached gingiva	**GM**	gingival margin	**tooth 1**	molar
C	cementum	**IDS**	interdental septum	**tooth 2**	molar
DGF	dentogingival fiber	**JE**	junctional epithelium	**TS**	transeptal fiber group
DPF	dentoperiostal fiber				

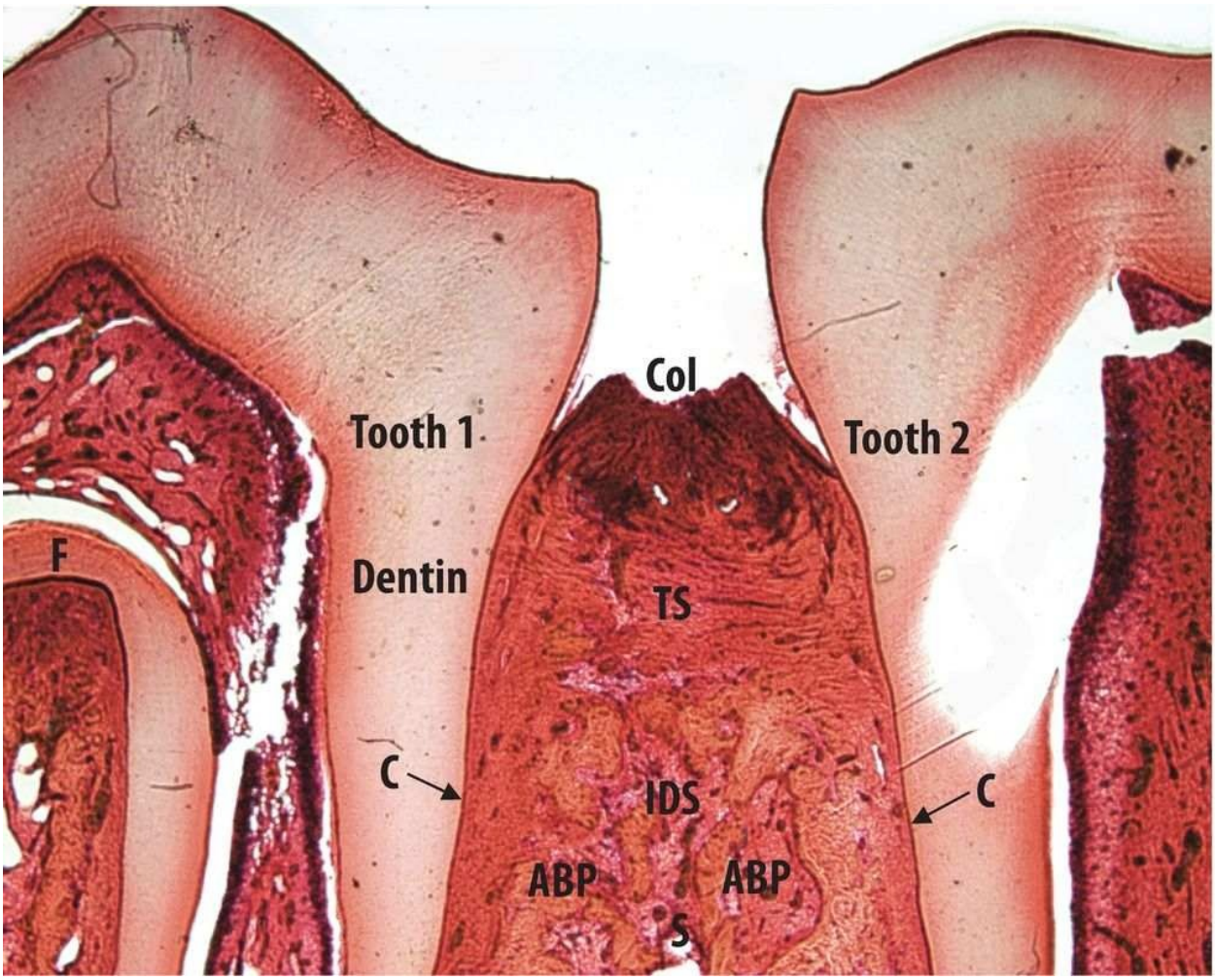

FIGURE 1

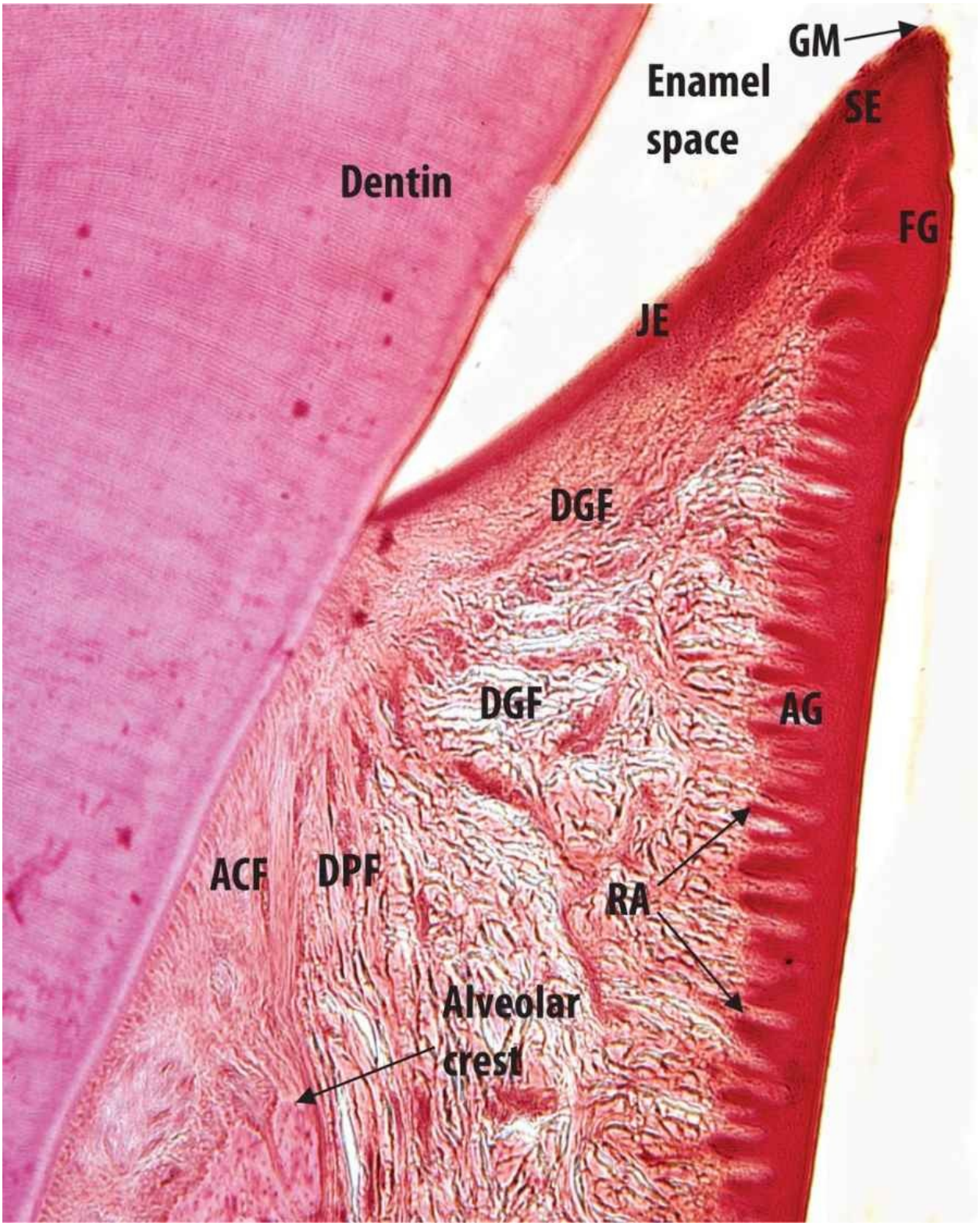
GM
Enamel space
SE
Dentin
FG
JE
DGF
DGF
AG
ACF
DPF
RA
Alveolar crest

FIGURE 2

Summary of Histological Organization

I. LIPS

The **lips** control access to the **oral cavity** from the outside environment.

A. External Surface

The external surface is covered with thin **skin** and therefore possesses **hair follicles**, **sebaceous glands**, and **sweat glands**.

B. Transitional Zone

The **transitional zone** (**vermilion zone**) is the pink area of the lip. Here, the connective tissue papillae extend deep into the epidermis. Hair follicles and sweat glands are absent, whereas sebaceous glands are occasionally present.

C. Mucous Membrane

The vestibular aspect of the lip is lined by a **wet epithelium** (stratified squamous nonkeratinized) with numerous **minor mixed salivary glands** in the subepithelial connective tissue.

D. Core of the Lip

The core of the lip contains **skeletal muscle**.

II. TEETH

Teeth are composed of three calcified tissues and a loose connective tissue core, the pulp.

A. Enamel

Enamel is the hardest substance in the body. It is made by **ameloblasts**, cells no longer present in the erupted tooth. Enamel is present only in the crown.

B. Dentin

Dentin is a calcified, collagen-based material that constitutes the bulk of the **crown** and **root**; it surrounds the pulp. Dentin is made by **odontoblasts**, whose long processes remain in channels, the **dentinal tubules**, traversing the dentin. The odontoblast cell body forms the peripheral extent of the pulp.

C. Cementum

Cementum is located on the **root** of the tooth, surrounding the **dentin.** Cementum is a collagen-based, calcified material manufactured by **cementoblasts**, which may become entrapped and then are referred to as **cementocytes**. Fibers of the **periodontal ligament** are embedded in cementum and bone, thus suspending the tooth in its **bony socket**, the **alveolus**.

D. Pulp

The **pulp** is a gelatinous type of mesenchymal-appearing connective tissue that occupies the **pulp chamber**. It is richly supplied by **nerves** and **blood vessels**.

III. GINGIVA

The **gingiva** (gum) is that region of the oral mucosa that is closely applied to the **neck of the tooth** and is attached to the **alveolar bone**. It is covered by a **stratified squamous partially keratinized** (**parakeratotic**) **epithelium**. The underlying connective tissue is densely populated with thick bundles of type I collagen fibers.

IV. TONGUE

The **tongue** is a **muscular organ** whose oral region is freely moving; its root is attached to the floor of the pharynx. **Skeletal muscle** forms the core of the

tongue, among which groups of minor salivary glands are interspersed.

A. Oral Region (Anterior Two-Thirds)

The mucosa of the dorsal surface of the anterior two-thirds of the tongue is modified to form four types of lingual papillae.

1. Filiform Papillae

Filiform papillae are long and slender and are the most numerous. They form a roughened surface (especially in animals such as cats) and are distributed in parallel rows along the entire surface. They are covered by a **parakeratinized stratified squamous epithelium** (but bear no taste buds) over a **connective tissue core**.

2. Fungiform Papillae

Fungiform papillae are mushroom-shaped, are scattered among the filiform papillae, and may be recognized by their appearance as red dots. They contain **taste buds** along their dorsal aspect.

3. Foliate Papillae

Foliate papillae appear as longitudinal furrows along the side of the tongue near the posterior aspect of the anterior two-thirds. Their **taste buds** degenerate at an early age in humans. Serous **glands of von Ebner** are associated with these papillae.

4. Circumvallate Papillae

Circumvallate papillae are very large and form a V-shaped row at the border of the oral and pharyngeal portions of the tongue. Circumvallate papillae are each surrounded by a moat or groove, the walls of which contain **taste buds** in their **stratified squamous nonkeratinized epithelium**. Serous **glands of von Ebner** open into the base of the furrow. The connective tissue core of the circumvallate papilla possesses a rich nerve and vascular supply.

Taste buds. The classical description, as viewed with the light microscope, describes three types of cells, short basal cells (type IV), lightly staining sustentacular cells (types II and III), and dark neuroepithelial cells (type I).

B. Pharyngeal Region (Posterior One-Third)

The **mucosa** of the posterior one-third of the tongue presents numerous

lymphatic nodules that constitute the **lingual tonsils**.

V. PALATE

The **palate**, composed of hard and soft regions, separates the **oral** and **nasal cavities** from each other. Therefore, the palate possesses a **nasal** and an **oral aspect**. The **oral** aspect is covered by **stratified squamous epithelium** (**partially keratinized** on the hard palate), whereas the **nasal** aspect is covered by a **respiratory epithelium**. The **subepithelial connective tissue** presents dense collagen fibers interspersed with **adipose tissue** and **mucous glands**. The **core** of the hard palate houses a **bony shelf**, whereas that of the soft palate is composed of **skeletal muscle**.

VI. TOOTH DEVELOPMENT

Tooth development (**odontogenesis**) may be divided into several stages (see Graphic 13-1). These are named according to the morphology and/or the functional state of the developing tooth. **Dental lamina** is followed by **bud**, **cap**, and **bell stages**. Dentin formation initiates the **apposition stage**, followed by **root formation** and **eruption.** These stages occur in both **primary** (deciduous teeth) and **secondary** (permanent teeth) **dentition**.

CHAPTER 14

DIGESTIVE SYSTEM II

CHAPTER OUTLINE

GRAPHICS

Graphic 14-1 Stomach and Small Intestine p. 394
Graphic 14-2 Large Intestine p. 395

TABLES

Table 14-1 Principal Histological Features of the Digestive Tract p. 386
Table 14-2 Lifespans and Principal Secretions of the Epithelial Cells of the Stomach p. 387
Table 14-3 Hormones Produced by Cells of the Digestive Tract p. 387

PLATES

Plate 14-1 Esophagus p. 396
Figure 1 Esophagus x.s.
Figure 2 Esophagus. Human x.s.
Figure 3 Esophagus. Human x.s.
Figure 4 Esophagogastric junction l.s.
Plate 14-2 Stomach p. 398
Figure 1 Esophagogastric junction l.s.
Figure 2 Fundic stomach l.s.
Figure 3 Fundic stomach x.s.
Figure 4 Fundic stomach x.s.
Plate 14-3 Fundic stomach p. 400
Figure 1 Fundic stomach x.s.
Figure 2 Fundic gland. Stomach x.s.
Figure 3 Fundic gland. Stomach x.s.
Figure 4 Pyloric gland. Stomach. Human x.s.
Plate 14-4 Duodenum p. 402
Figure 1a Duodenum l.s.
Figure 1b Epithelium and core of villus
Figure 2 Duodenum l.s.
Figure 3a Duodenum x.s.
Figure 3b Duodenum x.s.
Plate 14-5 Jejunum, Ileum p. 404
Figure 1 Jejunum x.s.
Figure 2 Jejunum x.s.
Figure 3 Ileum. Human l.s.
Figure 4 Ileum x.s.
Plate 14-6 Colon, Appendix p. 406
Figure 1 Colon l.s.
Figure 2 Colon l.s.
Figure 3 Appendix x.s.
Figure 4 Anorectal junction. Human l.s.
Plate 14-7 Colon. Electron Microscopy (EM) p. 408
Figure 1 Colon. Rat. Electron microscopy.
Figure 2 Colon. Rat. Electron microscopy.
Plate 14-8 Colon, Scanning Electron Microscopy p. 409
Figure 1 Colon. Monkey. Scanning electron microscopy.

Review Plate 14-1 p. 410

Figure 1 Cardiac stomach. Dog x.s. Paraffin section
Figure 2 Cardiac stomach. Dog x.s. Paraffin section.
Figure 3 Cardiac stomach. Dog x.s. Paraffin section
Figure 4 Fundic stomach. Dog x.s. Paraffin section

Review Plate 14-2 p. 412

Figure 1 Duodenum x.s. Paraffin section
Figure 2 Duodenum x.s. Paraffin section
Figure 3 Duodenum. Auerbach's myenteric plexus l.s. Paraffin section
Figure 4 Colon x.s. Paraffin section.

The **alimentary canal** is an approximately 9-m long, hollow, tubular structure that extends from the oral cavity to the anus whose wall is modified along its length to perform the various facets of digestion.

- The oral cavity receives food and, via mastication and bolus formation, delivers it into the oral pharynx, from where it enters the esophagus and eventually the stomach.
- The gastric contents are reduced to an **acidic chyme**, which is transferred in small aliquots into the small intestine, where most digestion and absorption occur.
- The liquefied food residue passes into the large intestine, where the digestion is completed and water is resorbed.
- The solidified feces are then passed to the rectum for elimination through the anus.

A common architectural plan is evident for the alimentary tract from the esophagus to the anus, in that four distinct concentric layers may be recognized to constitute the wall of this long tubular structure. These layers are described from the lumen outward, and they form the general plan of the **digestive tract**. The cellular composition and the general plan are modified along the digestive tract as one proceeds from the esophagus to the anus (see Table 14-1, which depicts these alterations).

Table 14-1 Principal Histological Features of the Digestive Tract

Region	Epithelium	Epithelial Cell Types	Lamina Propria	Muscularis Mucosae	Submucosa	Muscularis Externa	Serosa/ Adventitia
Esophagus	Stratified squamous nonkeratinized		Esophageal cardiac glands	Longitudinal only	Esophageal glands proper	Inner circular; outer longitudinal; skeletal muscle in upper 1/3; mixed skeletal and smooth muscles in middle 1/3; smooth muscle in lower 1/3 of the esophagus	Adventitia except within the abdominal cavity where it is serosa
Cardiac stomach **Fundic stomach** **Pyloric stomach**	Simple columnar	Surface lining cells	Gastric glands; shallow gastric pits Deep gastric pits	Inner circular; outer longitudinal; some outermost circular	No glands	Inner oblique, middle circular, (well developed in pyloric region where it forms the pyloric sphincter) outermost longitudinal	Serosa
Duodenum	Simple columnar	Surface absorptive cells, goblet cells, DNES cells, Paneth cells	Crypts of Lieberkühn in small intestine	Inner circular; outer longitudinal	Brunner glands	Inner circular; outer longitudinal	Both serosa and adventitia
Jejunum **Ileum**			Peyer's patches, lymphoid nodules				Serosa
Colon		Same as small intestine but no Paneth cells in large intestine	Crypts of Lieberkühn in colon		No glands	Inner circular; outer longitudinal (modified to taeniae coli)	Both serosa and adventitia
Rectum			Shallow crypts of Lieberkühn			Inner circular; outer longitudinal	Adventitia
Anal canal	Simple cuboidal proximal to anal valves; Stratified squamous nonkeratinized distal to anal valves; stratified squamous keratinized at anus		Rectal columns; circumanal glands; hair follicles at anus with sebaceous glands	Inner circular; outer longitudinal	No glands; Internal and external hemorrhoidal plexuses, fibroelastic CT	Inner circular forms internal anal sphincter; outer longitudinal loses its muscular charactersitic to form a fibroelastic sheet	
Appendix	Simple columnar with goblet cells	Surface absorptive cells, goblet cells, DNES cells	Shallow crypts of Lieberkühn; lymphoid nodules extend into submucosa		No glands; lymphoid nodules; fibroelastic CT	Inner circular; outer longitudinal	Serosa

Muscularis mucosae is all smooth muscle except in the esophagus where the superior third is skeletal, middle third mixed, and inferior third is smooth.
DNES, diffuse neuroendrocine system; CT, connective tissue.

Layers of the Wall of the Alimentary Canal

Mucosa

The innermost layer directly surrounding the lumen is known as the **mucosa**, which is composed of three concentric layers: a **wet epithelial lining** with secretory and absorptive functions; a connective tissue **lamina propria** containing glands and components of the blood and lymph circulatory systems; and a **muscularis mucosae**, usually consisting of two thin smooth muscle layers, responsible for the mobility of the mucosa.

Submucosa

The **submucosa** is a coarser connective tissue component that physically

supports the mucosa and provides neural, vascular, and lymphatic supply to the mucosa. Moreover, in some regions of the alimentary canal (esophagus and duodenum), the submucosa houses glands.

Muscularis Externa

The **muscularis externa** usually consists of an **inner circular** and an **outer longitudinal smooth muscle layer**, which is modified in certain regions of the alimentary canal. Although these layers are described as circularly or longitudinally arranged, they are actually wrapped around the alimentary canal in tight and loose helices, respectively. Vascular and neural plexuses reside between the muscle layers and between the submucosa and the muscularis externa. The muscularis externa functions in churning and propelling the luminal contents along the digestive tract via peristaltic action. Thus, as the circular muscles reduce the diameter of the lumen, preventing the movement of the luminal contents in a proximal direction (toward the mouth), the longitudinal muscles contract in such a fashion as to push the luminal contents in a distal direction (toward the anus).

Serosa or Adventitia

The outermost layer of the alimentary canal is either a serosa or an adventitia. The intraperitoneal regions of the alimentary canal, that is, those that are suspended by peritoneum, possess a **serosa**. This structure consists of connective tissue covered by a **mesothelium** (simple squamous epithelium), which reduces frictional forces during digestive movements. Other regions of the alimentary tract are firmly attached to surrounding structures by connective tissue fibers. These regions possess an **adventitia**.

Regions of the Alimentary Canal

Esophagus

The **esophagus** is a short muscular tube whose mucosa is composed of a **stratified squamous nonkeratinized epithelium**, a loose type of connective tissue, the **lamina propria**, housing mucus-producing esophageal **cardiac glands**, and only longitudinally oriented smooth muscle fibers of the **muscularis**

mucosae. The submucosa of this organ is composed of dense irregular collagenous connective tissue interspersed with elastic fibers. This is one of the two regions of the alimentary canal (the other is the duodenum) that houses glands in its submucosa. These glands are the mucus-producing **esophageal glands proper**. The **muscularis externa** of the esophagus is composed of **inner circular** and **outer longitudinal layers**. Those in the proximal (upper) one-third are composed of **skeletal**, those in the middle one-third **skeletal** and **smooth**, whereas those in the distal (lower) one-third **smooth muscle**. The esophagus functions in conveying boluses of food from the pharynx into the stomach.

Stomach

Based on the types of glands in its lamina propria, histologically, the stomach is subdivided into three regions: **cardia**, **fundus**, and **pylorus** (see Graphic 14-1). The mucosa of the empty stomach exhibits longitudinal folds, known as **rugae**. The luminal surface, lined by a simple columnar epithelium (**surface lining cells**), displays **foveolae (gastric pits)**, whose base is perforated by several gastric glands of the lamina propria.

All **gastric glands** are composed of **parietal (oxyntic) cells**, **mucous neck cells, surface lining cells, diffuse neuroendocrine system cells (DNES cells**, also known as **APUD cells)**, and **regenerative cells**. **Fundic glands**, in addition, also possess **chief (zymogenic) cells** (see Table 14-2).

- **Oxyntic cells** produce **HCl** and **gastric intrinsic factor**, a glycoprotein that binds to and forms a complex with vitamin B_{12} in the gastric lumen. When this complex reaches the ileum, it binds to specific receptors on the surface absorptive cells, and the vitamin becomes absorbed. Oxyntic cells possess intracellular canaliculi and a complex tubulovesicular system.
- **Mucous neck cells** manufacture *soluble mucus* that becomes part of chyme and by lubricating it, eases its movement within the lumen of the stomach.
- **Surface lining cells** manufacture visible mucus that adheres to the lining of the stomach, protecting it from autodigestion.
- The various types of **DNES cells** produce hormones such as **gastrin**, **somatostatin**, **secretin**, and **cholecystokinin**. (See Table 14-3 for hormones produced by DNES cells of the alimentary canal.)
- **Regenerative cells**, located mainly in the neck and isthmus, replace the epithelial lining of the stomach and the cells of the glands.
- **Chief cells**, located in the base of the fundic glands, produce precursors of

enzymes (**pepsin**, **rennin**, and **lipase**).

Table 14-2 Life Spans and Principal Secretions of the Epithelial Cells of the Stomach

Gastric Glands of the Stomach	Approximent Life Span of the Cells	Secretions
Surface lining cells	3–5 d	Visible mucus
Mucous neck cells	6 d	Soluble mucus
Parietal cells	200 d	Hydrochloric acid, gastric intrinsic factor
Chief cells	60–90 d	Pepsin, rennin, lipase precursors
DNES cells	60–90 d	Gastrin, somatostatin, secretin, cholecystokinin
Regenerative cells	Function to replace epithelial lining of stomach and cells of glands	

Small Intestine

The **small intestine** has three regions: the **duodenum**, **jejunum**, and **ileum**. The mucosa of all three regions displays **villi**, extensions of the lamina propria, covered by a simple columnar type of epithelium (see Graphic 14-1). The epithelium is composed of goblet, surface absorptive, and DNES cells.

- **Goblet cells** produce **mucinogen** that becomes hydrated to form **mucin**, which, when mixed with the luminal contents of the duodenum, becomes known as **mucus**.
- **DNES cells** release various hormones (e.g., **secretin**, **motilin**, **neurotensin**, **cholecystokinin**, **gastric inhibitory peptide**, and **gastrin**; see Table 14-3 for hormones produced by DNES cells of the alimentary canal).
- The tall, columnar **surface absorptive cells** possess numerous **microvilli** covered by a thick glycocalyx composed of several enzymes. These cells function in absorption of lipids, amino acids, and carbohydrates. Long chained lipids, in the form of **chylomicrons**, are delivered to the **lacteals**, blindly ending lymphatic channels of the villus.

Table 14-3 Hormones Produced by Cells of the Digestive Tract

Hormone	Location	Action
Cholecystokinin (CKK)	Small intestine	Contraction of gallbladder; release of pancreatic enzymes
Gastric inhibitory peptide	Small intestine	Inhibits HCl secretion
Gastrin	Stomach	Stimulates secretion of HCl and gastric enzymes
Ghrelin	Stomach	Maintains constant intraluminal pressure in the stomach; induces hunger; modulates smooth muscle tension in muscularis externa
Glicentin	Stomach; large intestine	Stimulates hepatocytic glycogenolysis
Glucagon	Stomach; duodenum	Stimulates hepatocytic glycogenolysis
Motilin	Small intestine	Increases intestinal peristalsis
Neurotensin	Small intestine	Decreases intestinal peristalsis; stimulates blood flow to the ileum
Secretin	Small intestine	Stimulates bicarbonate secretion by the pancreas
Serotonin	Stomach; small intestine; large intestine	Increases intestinal peristalsis
Somatostatin	Stomach; duodenum	Inhibits DNES cells in the vicinity of the release
Substance P	Stomach; small intestine; large intestine	Increases intestinal peristalsis
Human epidermal growth factor (urogastrone)	Duodenal (Brunner's) glands	Inhibits HCl secretion; increases epithelial cell mitosis
Vasoactive intestinal peptide	Stomach; small intestine; large intestine	Increases intestinal peristalsis; stimulates secretion of ions and water by the digestive tract

DNES, diffuse neuroendocrine system.

Simple tubular glands of the lamina propria, **the crypts of Lieberkühn**, open into the intervillar spaces. These crypts are composed of simple columnar cells (similar to surface absorptive cells), goblet (and oligomucous) cells, DNES, and regenerative cells, as well as **Paneth cells**. The last are located in the base of the crypts and house large secretory granules believed to contain the antibacterial enzyme **lysozyme** as well as other agents, such as **defensin** and **tumor necrosis factor-**α.

- The lamina propria of the ileum houses large accumulations of lymphatic nodules, **Peyer's patches**. The surface epithelium interposed between Peyer's patches and the lumen of the ileum instead of being composed of simple columnar cells is formed by **M cells** (see below).

The submucosa of the duodenum contains numerous glands, **duodenal (Brunner's) glands**, that produce an alkaline, mucin-containing fluid that protects the intestinal lining. They also manufacture **urogastrone (human epidermal growth factor)**, a polypeptide that inhibits HCl production and enhances cell division of regenerative cells.

Large Intestine

The **large intestine** is subdivided into the **cecum**, the **ascending**, **transverse**, **descending**, and **sigmoid colons**, the **rectum**, the **anal canal**, and the **appendix** (see Graphic 14-2). The large intestine possesses no villi but does house **crypts of Lieberkühn** in its lamina propria. The epithelial lining of the lumen and of the crypts is composed of **goblet** (and **oligomucous**) **cells, surface absorptive cells, regenerative cells**, and occasional **DNES cells**. There are no Paneth cells in the large intestine, with the possible exception of the appendix. The large intestine functions in the absorption of the remaining amino acids, lipids, and carbohydrates, as well as fluids, electrolytes, and certain vitamins, and it also is responsible for the compaction of **feces**.

Histophysiology

I. PROGRESS OF FOOD THROUGH THE ALIMENTARY CANAL

The amount of time that the ingested food spends in various regions of the alimentary canal depends on a multitude of factors, including the chemical components of the food. For instance, the more fat it contains, the longer time it spends being digested. The average meal ingested spends 3 to 5 hours in the stomach, 6 to 12 hours in the small intestine, and 30 to 40 hours in the large intestine. For the sake of completeness, it should be noted that once a bolus enters the esophagus, it takes it approximately 5 seconds to reach the stomach.

II. STOMACH

The **stomach** functions in acidifying and converting the semisolid **bolus** into the viscous fluid, **chyme**, which undergoes initial digestion and is delivered into the **duodenum** in small quantities.

The gastric mucosa is lined by a simple columnar epithelium whose **surface lining cells** (not goblet cells) produce a mucous substance (visible mucus) that

coats and protects the stomach lining from the low pH environment and from autodigestion.

The lamina propria of the stomach houses **gastric glands**; depending on the region of the stomach, these are cardiac, fundic, or pyloric. **Fundic glands** are composed of five cell types: parietal (oxyntic), mucous neck, chief (zymogenic), DNES, and regenerative cells. Neither **cardiac** nor **pyloric glands** possess chief cells.

Parietal cells have a lifespan of approximately 200 days; they secrete hydrochloric acid (HCl) into **intracellular canaliculi**. These cells alter their morphology during HCl secretion, in that they increase their number of **microvilli** that project into the intracellular canaliculi. It is believed that these microvilli are stored as the **tubulovesicular system**, flanking the intracellular canaliculi when the cell is not secreting HCl. The production of HCl is dependent on gastrin, histamine, and acetylcholine binding to their respective receptors on the parietal cell basal membrane.

Additionally, parietal cells also secrete **gastric intrinsic factor**, a glycoprotein that binds to and forms a complex with vitamin B_{12} in the gastric lumen. When this complex reaches the ileum, it binds to specific receptors on the surface absorptive cells, and the vitamin becomes absorbed. **Mucous neck cells** are located in the neck of the gastric glands. As described above, they secrete a **mucus** (soluble mucus) that is distinct from that secreted by surface lining cells.

Chief cells are located in the deep aspect of fundic glands. They secrete precursors of enzymes **pepsin**, **rennin**, and **lipase**, which initiate digestion in the stomach.

Enteroendocrine cells (DNES cells) belong to cells of the diffuse neuroendocrine system and are known by several synonyms. Although as a group these cells produce a number of different hormones, it is believed that each cell is capable of producing only a single hormone. The hormones that these cells produce may enter vascular or lymphatic channels, but the target cells for most of these hormones are in the vicinity of their release; therefore, these hormones are referred to as **paracrine hormones**. (See Table 14-3 for hormones produced by the alimentary canal.)

III. SMALL INTESTINE

The luminal aspect of the small intestine is modified to increase its surface area. These modifications range from the macroscopic, **plicae circulares** (increases

two to three times), through the microscopic, **villi** (increased 10 times), to the electron microscopic, **microvilli** (increased 20 times), for a total increase of approximately 400 to 600 times.

A. Villi

Villi are lined by a simple columnar epithelium composed of surface absorptive cells, goblet cells, and DNES cells.

Surface absorptive cells possess dense accumulations of microvilli, forming the **striated border**. Their tips have a thick coat of **glycocalyx**, rich in **disaccharidases** and **dipeptidases**. These cells function in absorption of sugars, amino acids, fatty acids, monoglycerides, electrolytes, water, and many other substances. These epithelial cells also participate in the immune defense of the body by manufacturing **secretory protein**, which binds to the J protein component of the antibody dimer and protects what is now known as **secretory immunoglobulin A (sIgA)** as it traverses the surface absorptive cell and enters the intestinal lumen. A small fraction of the sIgA acts within the lumen of the gut to eliminate antigenic invaders, but the bulk of the sIgA is reabsorbed by the surface absorptive cells, which release them into the blood vessels of the lamina propria. The sIgA is delivered into the liver where it is secreted into the forming bile and eventually into the lumen of the duodenum to combat antigens. This path of the sIgA is referred to as the **enterohepatic circulation** of the secretory IgA.

Goblet cells produce **mucinogen**, which, when released into the intestinal lumen, becomes hydrated, forming **mucin**, a slippery substance that, when mixed with material in its vicinity, becomes the substance known as **mucus**. It is the mucus that protects the intestinal lining.

B. Crypts of Lieberkühn

The simple tubular glands of the lamina propria are known as the **crypts of Lieberkühn**. They open into the intervillar spaces and are lined by a simple columnar epithelium composed of columnar cells (surface absorptive cells), goblet cells, DNES cells, regenerative cells, and Paneth cells.

Regenerative cells are located in the basal half of the crypts of Lieberkühn and function as a population of stem cells that replace the entire intestinal epithelium every 4 to 7 days.

Paneth cells are located in the base of the crypts of Lieberkühn and are easily recognized by their large apical granules. These cells manufacture the

enzyme **lysozyme**, an antibacterial agent as well as defensins and tumor necrosis factor-α.

C. Brunner's Glands (Duodenal Glands)

Brunner's glands are located in the **submucosa** of the duodenum. These glands produce an alkaline-rich mucin-containing fluid that buffers the acidic chyme entering the duodenum from the stomach. Additionally, Brunner's glands manufacture and release **urogastrone** (**human epidermal growth factor**), which functions to inhibit HCl release by parietal cells and also to enhance the replacement of the epithelial cells lining the alimentary canal.

IV. GUT-ASSOCIATED LYMPHOID TISSUE

Since the lumen of the digestive tract is rich in antigenic substances, bacteria, and toxins and since only a thin simple columnar epithelium separates the richly vascularized connective tissue from this threatening milieu, the lamina propria of the intestines is well endowed with lymphoid elements. These include scattered cells (B cells, T cells, plasma cells, mast cells, macrophages, etc.), individual lymphatic nodules, and, in the ileum, **Peyer's patches**, clusters of lymphatic nodules. Regions where lymphatic nodules come in contact with the epithelial lining of the intestines display flattened cells that form the interface between the lumen and the lymphatic nodule. These cells are **M cells (microfold cells)** that phagocytose but do not process antigens and transport them, via clathrin-coated vesicles, to the basal aspect of the cell. The antigens are released into the lamina propria for uptake by antigen-presenting cells and dendritic cells.

V. MICRIOBIOTA OF THE LARGE INTESTINE

The colon is inhabited by trillions of mostly **commensal microorganisms**, a significant portion of the **human microbiota** that, according to recent investigations, has a direct affect on the individual's well-being. Although numerous reports have been published concerning the human microbiota, including its combined genome, known as the **microbiome**, the roles of these microorganisms are just beginning to be understood. It appears that the principal inhabitants of the human colon belong to one of two phyla, *Bacteriodes* and *Prevotella*, and, depending on the individual, one or the other is more common.

It has been reported that as an individual alters his/her diet, ages, or becomes more infirm, the predominant flora may be displaced by members of other phyla. These changes in the microbiota may be responsible for obesity and type 2 diabetes in some individuals.

VI. DIGESTION AND ABSORPTION

A. Carbohydrates

- **Amylases**, present in the saliva and in the pancreatic secretion, hydrolyze carbohydrates to disaccharides.
- **Oligo- and disaccharidases**, present in the glycocalyx of surface absorptive cells, break down oligo- and disaccharides into monosaccharides (glucose and galactose) that enter the surface absorptive cell requiring active transport using **sugar-glucose transporter-1**. The cells then release the glucose and galactose into the lamina propria where these sugars enter the circulatory system for transport to the liver.

B. Proteins

- **Proteins**, denatured by HCl in the lumen of the stomach, are hydrolyzed (by the enzyme **pepsin**) into **polypeptides**.
- These are further broken down into **tri-** and **dipeptides** by proteases of the pancreatic secretions.
- **Tri-** and **dipeptidases** of the glycocalyx hydrolyze dipeptides into individual amino acids, which enter the surface absorptive cells involving active transport and are transferred into the lamina propria where they enter the capillary network to be transported to the liver.

C. Lipids

- **Pancreatic lipase** breaks lipids down into **fatty acids**, **monoglycerides**, and **glycerol** within the lumen of the duodenum and proximal jejunum.
- Bile salts, delivered from the gallbladder, emulsify the fatty acids and monoglycerides, forming **micelles**, which, along with glycerol, diffuse into the surface absorptive cells.
- Within these cells, they enter the **smooth endoplasmic reticulum**, are

reesterified to **triglycerides**, and are covered by a coat of protein within the Golgi apparatus, forming lipoprotein droplets known as **chylomicrons**.

- Chylomicrons exit these cells at their basolateral membranes and enter the **lacteals** of the villi, contributing to the formation of **chyle**.
- Chyle enters the lymph vascular system, makes its way to the thoracic duct, and then into the venous system at the junction of the left internal jugular vein and left brachiocephalic vein.
- Fatty acids that are shorter than 12 carbon chains in length pass through the surface absorptive cells without being reesterified and gain entrance to the blood capillaries of the villi.

D. Water and Ions

Water and ions are absorbed through the surface absorptive cells of the small and the large intestine.

VII. THE COMPOSITION OF FECES

Feces is compacted in the large intestine where terminal digestion occurs, and water, along with various ions, is removed during the compaction process, but mucus is added to permit the components of feces to adhere to each other. Even though water and electrolytes are absorbed through the surface absorptive cells of the small and the large intestines, feces is still composed mostly of water. In fact, of the approximately 100 mL of feces eliminated on a daily basis, 75% is water. The remainder is roughage (7%), dead bacteria (7%), lipids (5%), inorganic material (5%), and the residual three components, bile pigment, undigested proteins, and dead cells, which constitute the final 1%.

CLINICAL CONSIDERATIONS

Crohn's Disease

Crohn's disease is a subcategory of **inflammatory bowel disease**, a condition of unknown etiology. It usually involves the small intestine or the colon but may affect any region of the digestive tract, from the esophagus to the anus, as well as extra-alimentary canal structures such as the skin, the kidney, and the larynx. It is characterized by patchy ulcers and deep fistulas in the intestinal

wall. Clinical manifestations include abdominal pain, diarrhea, and fever, and these recur after various periods of ever shortening remission.

Mallory-Weiss Syndrome

Approximately 4% to 6% of the bleeding from the upper GI tract is attributable to **Mallory-Weiss syndrome**. This is a laceration of the lower esophagus or the cardiac/fundic region of the stomach as a result of powerful vomiting or sometimes strenuous hiccuping. Frequently, the bleeding is self-limiting, but occasionally, it requires surgical intervention.

Peptic Ulcers

Peptic ulcers are areas of the stomach, but mostly of the duodenum, that are denuded of the epithelial lining due to the action of the acid chyme. Most commonly, the underlying reasons are *Helicobacter pylori* infections and the use of aspirin, corticosteroids, and nonsteroidal antiinflammatory drugs (NSAIDs). The bacteria, *H. pylori*, are able to live in the mucous substance lining the gastric epithelium probably by forming a protective envelope of bicarbonate buffer around themselves that neutralizes the acidic millieu. It is now believed that strains of this bacterium that possess *cagA* gene are the the causative agents of peptic ulcers. Interestingly, people who smoke and/or drink alcoholic beverages develop peptic ulcers more frequently than do nonsmokers and nondrinkers. The symptoms involve mild to sharp pain in the midline of the lower thoracic and upper abdominal regions.

Zollinger-Ellison Syndrome

Zollinger-Ellison syndrome is a cancerous lesion of gastrin-producing cells in the stomach, duodenum, or the pancreas, resulting in the overproduction of HCl by parietal cells of the stomach and the formation of numeorus recurrent peptic ulcers. A high blood level of gastrin, especially after intravenous administration of secretin, usually is a strong indicator of this syndrome.

Antibiotic-Associated Colitis

Antibiotics such as ampicillin, cephalosporin, and clindamycin often cause an imbalance in the intestinal bacterial flora, permitting the vigorous proliferation of *Clostridium difficile*, resulting in infection by this organism. The two major toxins (toxin A and toxin B) produced by *C. difficile* frequently cause inflammation of the sigmoid colon. Depending on the severity of the infection, the patient will suffer from abdominal cramps, loose stool, bloody diarrhea,

fever, and, in extreme cases, dehydration and perforation of the bowel.

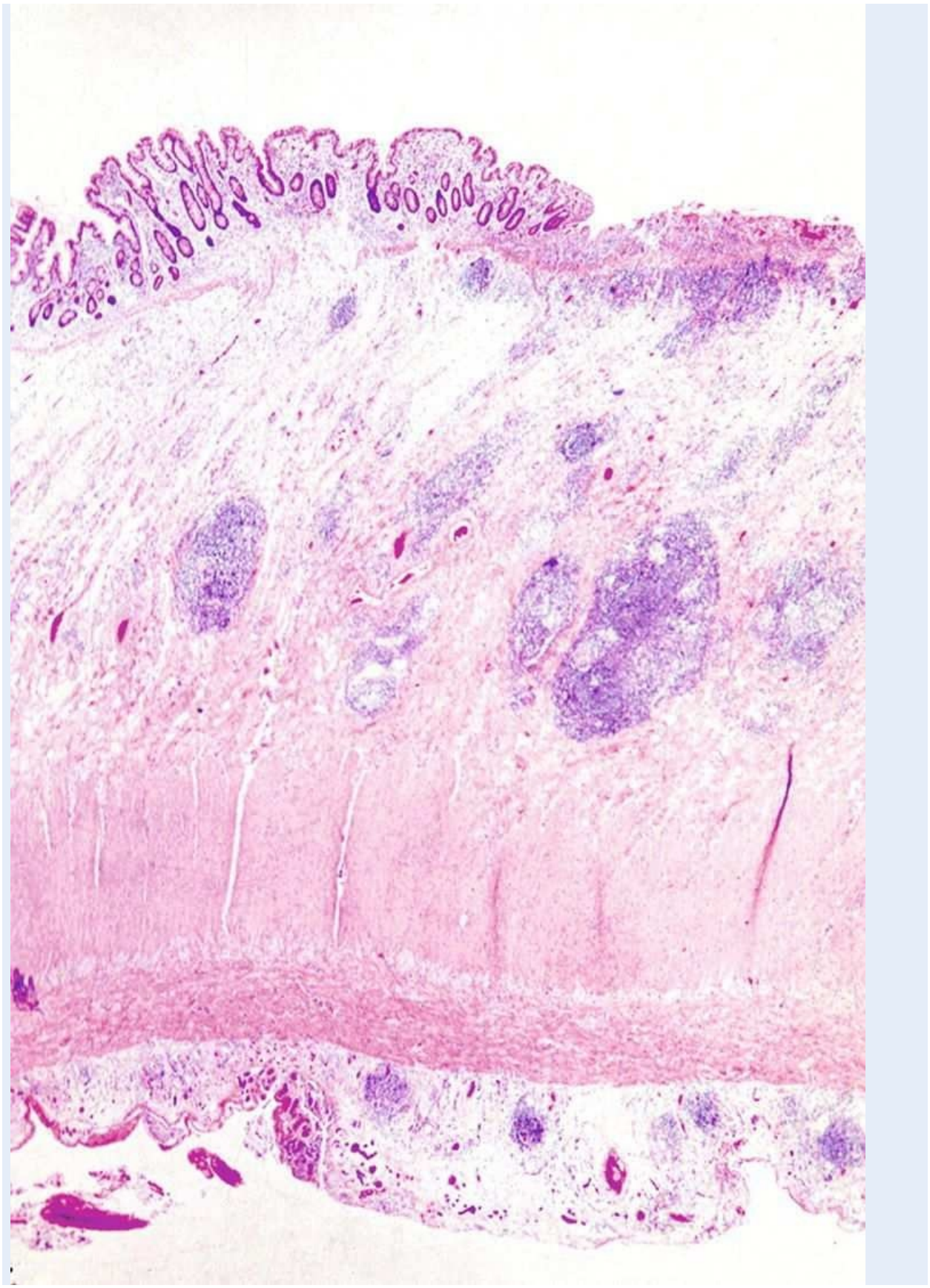

This figure is from the colon of a patient with Crohn's disease displaying ulceration of the mucosa, a hypertrophied submucosa with clusters of lymphoid elements, as well as smaller aggregates of lymphoid elements in the subserosal connective tissue adjacent to the muscularis externa. (Reprinted from Rubin E, Strayer DS, et al., eds. Rubin's Pathology. Clinicopathologic Foundations of Medicine, 7th ed. Baltimore: Lippincott Williams & Wilkins, 2014. p. 804, with permission.)

Hiatal Hernia

Hiatal hernia is a condition in which a region of the stomach herniates through the **esophageal hiatus** of the diaphragm. It may be of two types, sliding and paraesophageal hiatal hernia. In the former condition, the cardioesophageal junction and the cardiac region of the stomach slide in and out of the thorax, whereas in the latter case, the cardioesophageal junction remains in its normal place, below the diaphragm, but a part (or occasionally all) of the stomach pushes into the thorax and is positioned next to the esophagus. Usually, hiatal hernia is asymptomatic, although acid reflux disease is common in patients afflicted with this condition.

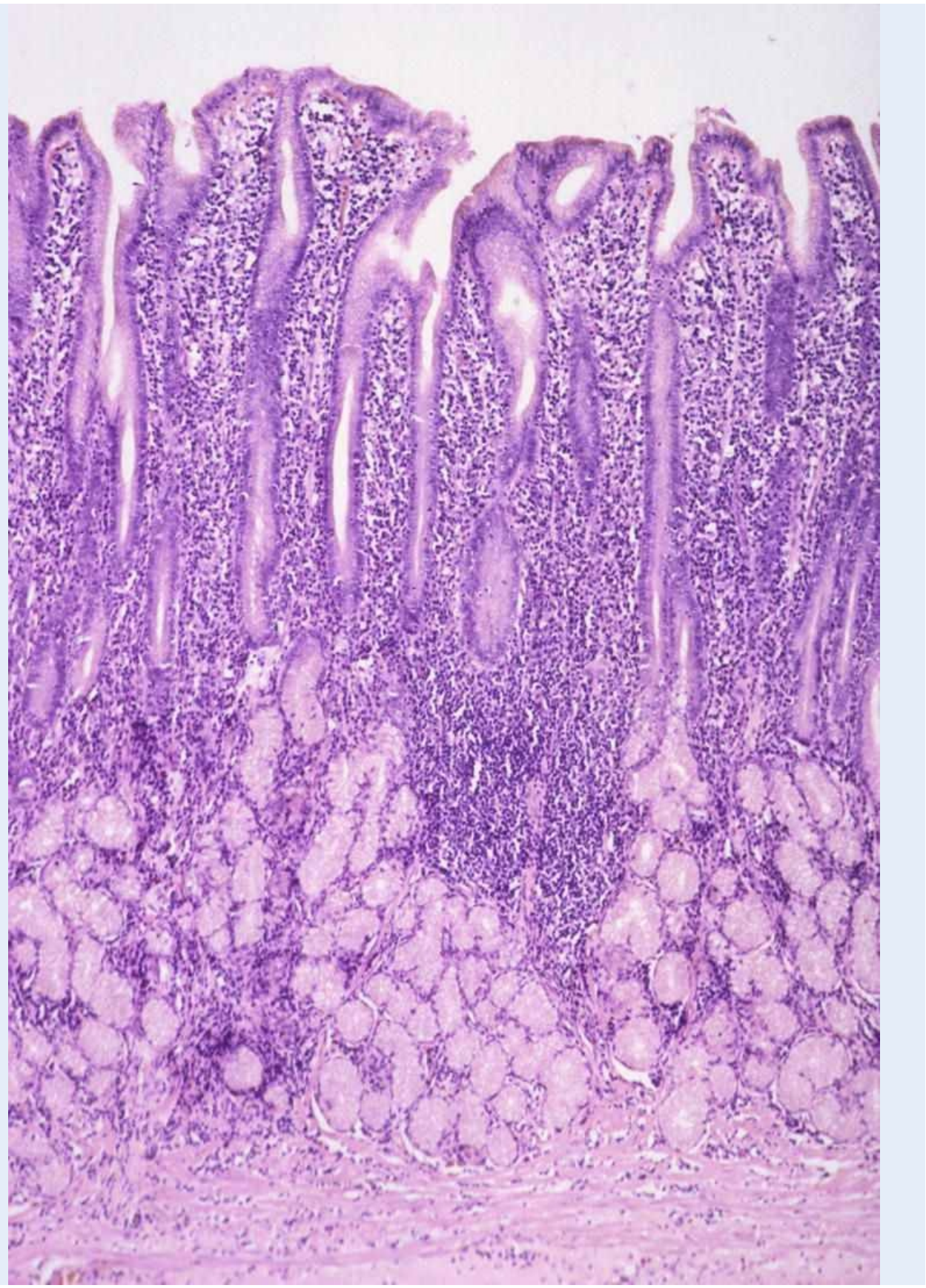

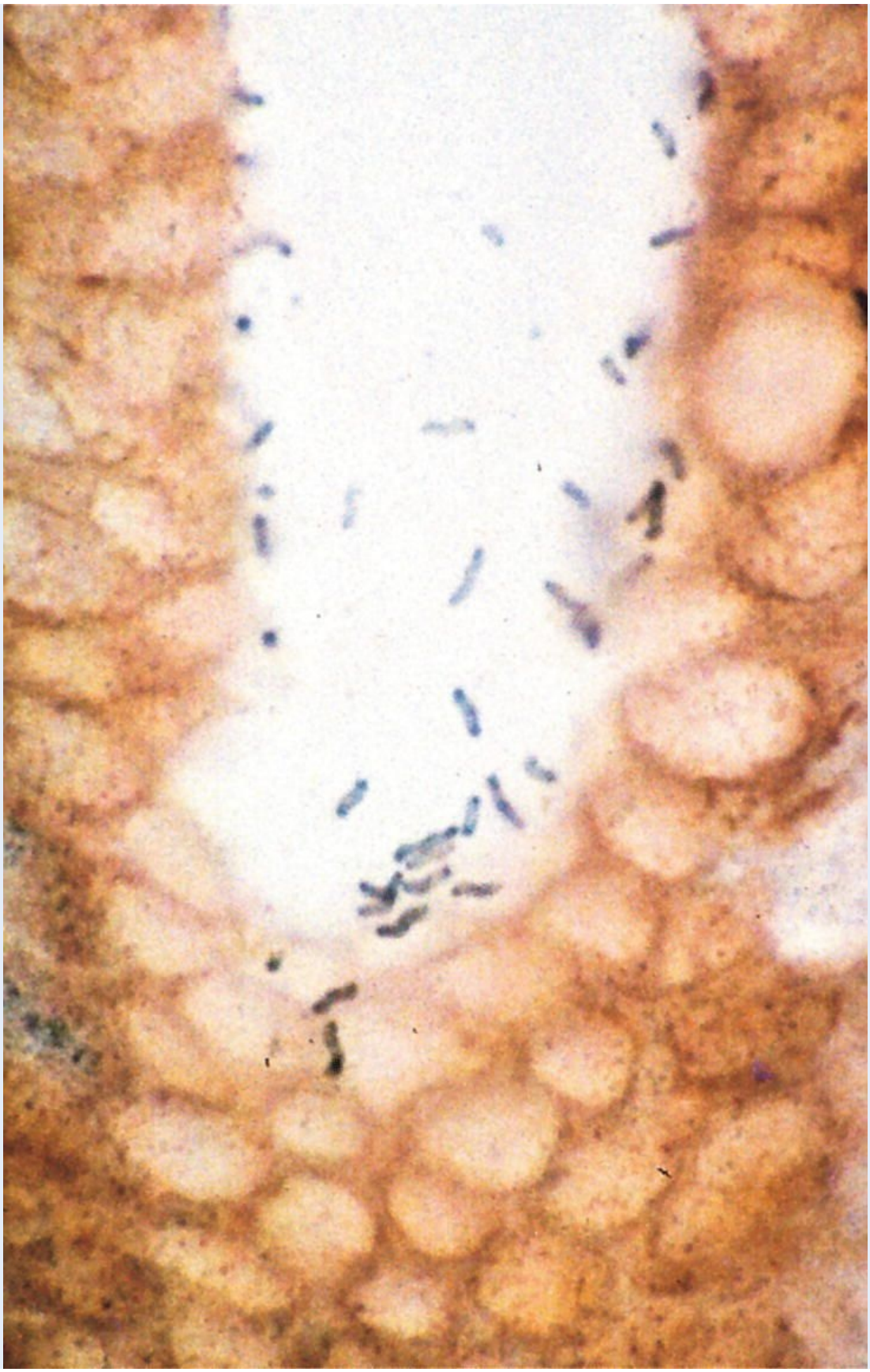

A. This figure is from a patient with an active *H. pylori* infection that resulted in chronic gastritis, a condition that may progress to peptic ulcer disease. Observe that the lamina propria has a heavy infiltrate of lymphocytes and plasma cells. **B.** A high magnification of the surface lining cells stained with silver display the presence of *H. pylori* as small, curved rods. (Reprinted from Rubin E, Strayer DS, et al., eds. Rubin's Pathology. Clinicopathologic Foundations of Medicine, 7th ed. Baltimore: Lippincott Williams & Wilkins, 2014. p. 764, with permission.)

GRAPHIC 14-1 Stomach and Small Intestine

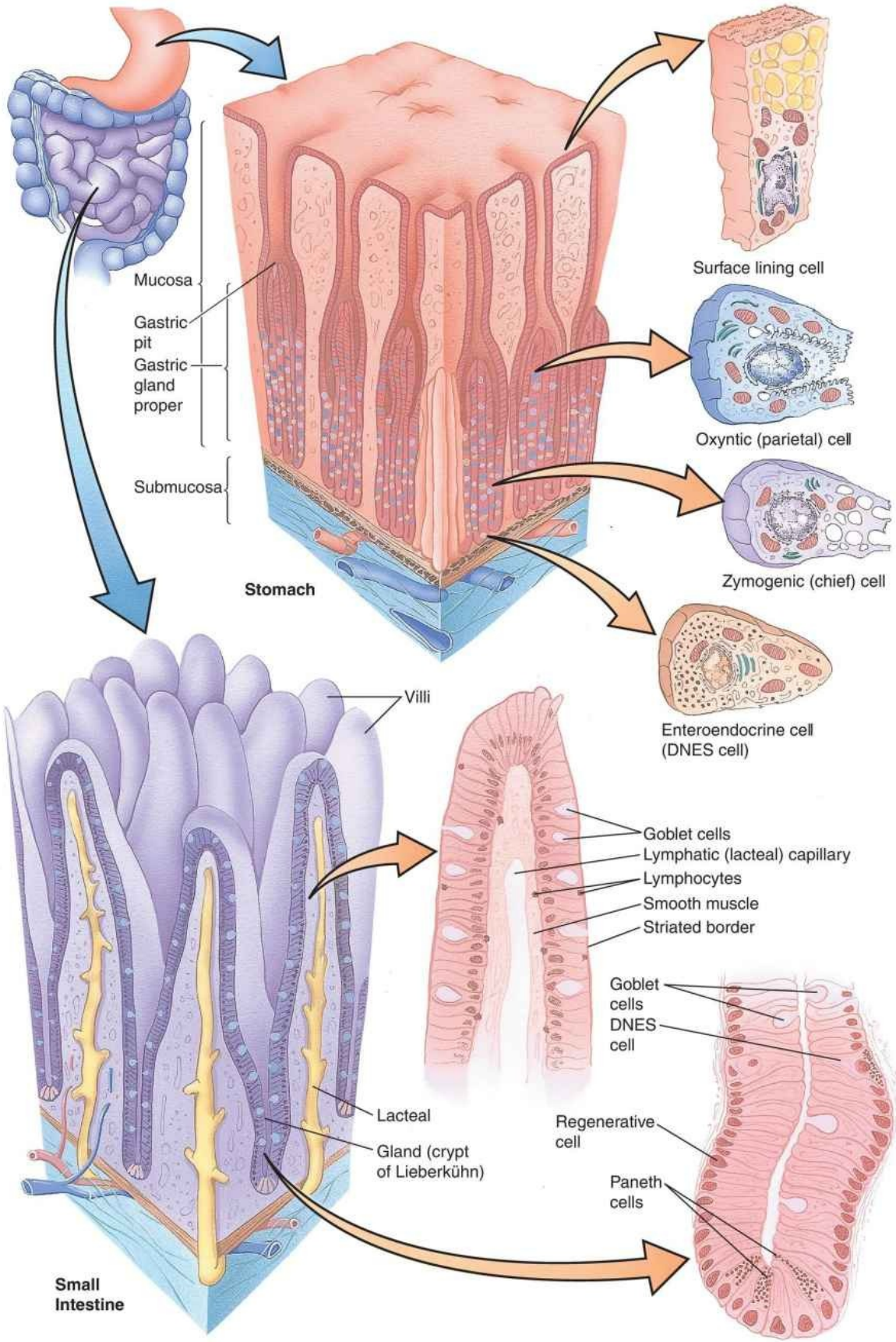
Mucosa
Gastric pit
Gastric gland proper
Submucosa
Stomach
Surface lining cell
Oxyntic (parietal) cell
Zymogenic (chief) cell
Enteroendocrine cell (DNES cell)
Villi
Goblet cells
Lymphatic (lacteal) capillary
Lymphocytes
Smooth muscle
Striated border
Goblet cells
DNES cell
Regenerative cell
Paneth cells
Lacteal
Gland (crypt of Lieberkühn)
Small Intestine

GRAPHIC 14-2 Large Intestine

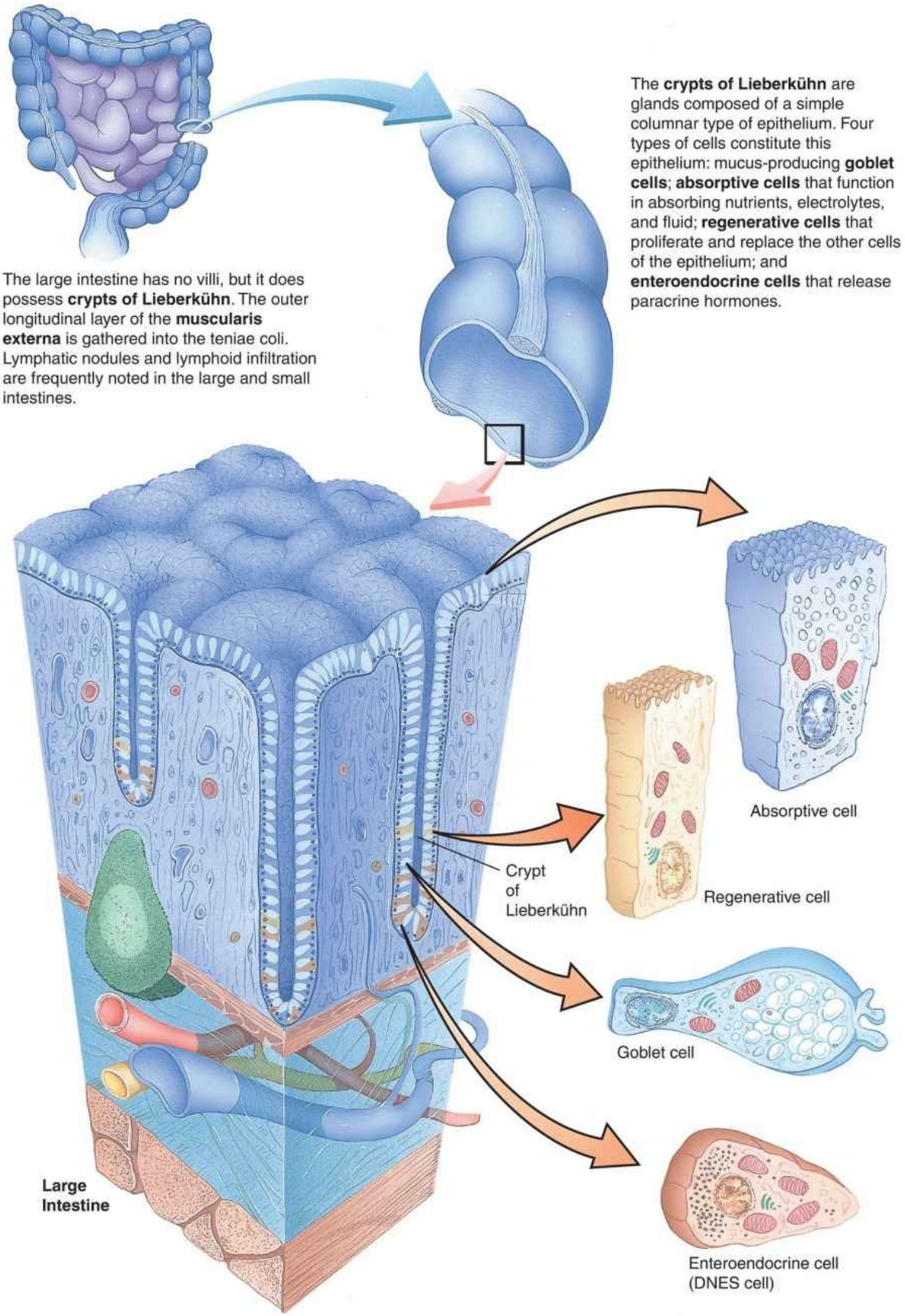
The large intestine has no villi, but it does possess **crypts of Lieberkühn**. The outer longitudinal layer of the **muscularis externa** is gathered into the teniae coli. Lymphatic nodules and lymphoid infiltration are frequently noted in the large and small intestines.
The **crypts of Lieberkühn** are glands composed of a simple columnar type of epithelium. Four types of cells constitute this epithelium: mucus-producing **goblet cells**; **absorptive cells** that function in absorbing nutrients, electrolytes, and fluid; **regenerative cells** that proliferate and replace the other cells of the epithelium; and **enteroendocrine cells** that release paracrine hormones.
Absorptive cell
Crypt of Lieberkühn
Regenerative cell
Goblet cell
Large Intestine
Enteroendocrine cell (DNES cell)

PLATE 14-1 Esophagus

FIGURE 1 Esophagus. x.s. Paraffin section. ×14.

This photomicrograph of a cross-section of the lower one-third of the esophagus displays the general structure of the digestive tract. The **lumen** (L) is lined by a stratified squamous nonkeratinized **epithelium** (Ep) lying on a thin **lamina propria** (LP) that is surrounded by the **muscularis mucosae** (MM). The **submucosa** (Sm) contains glands and is surrounded by the **muscularis externa** (ME), composed of an **inner circular** (IC) and an **outer longitudinal** (OL) layer. The outermost tunic of the esophagus is the fibroelastic **adventitia** (Ad). A region similar to the *boxed area* is presented at a higher magnification in Figure 2.

FIGURE 2 Esophagus. Human. x.s. Paraffin section. ×132.

This photomicrograph is a higher magnification of a region similar to the *boxed area* of the previous figure. The **mucosa** (M) of the esophagus consists of a stratified squamous nonkeratinized **epithelium** (Ep), a loose collagenous connective tissue layer, the **lamina propria** (LP), and a longitudinally oriented smooth muscle layer, the **muscularis mucosae** (MM). The **submucosa** (Sm) is composed of a coarser collagenous **connective tissue** (CT), housing **blood vessels** (BV) and various connective tissue cells whose **nuclei** (N) are evident.

FIGURE 3 Esophagus. Human. x.s. Paraffin section. ×132.

The **lamina propria** (LP) and **submucosa** (Sm) of the esophagus are separated from each other by the longitudinally oriented smooth muscle bundles, the **muscularis mucosae** (MM). Observe that the lamina propria is a very vascular connective tissue, housing numerous **blood vessels** (BV) and **lymph vessels** (LV), whose valves (*arrow*) indicate the direction of lymph flow. The submucosa also displays numerous **blood vessels** (BV) as well as the presence of the **esophageal glands proper** (EG), which produce a mucous secretion to lubricate

the lining of the esophagus.

FIGURE 4 Esophagogastric junction. l.s. Dog. Paraffin section. ×14.

The junction of the **esophagus** (Es) and **cardiac stomach** (CS) is very abrupt, as evidenced by the sudden change of the **stratified squamous epithelium** (SE) to the **simple columnar epithelium** (CE) of the stomach. Note that the **esophageal glands proper** (EG) continue for a short distance into the **submucosa** (Sm) of the stomach. Observe also the presence of gastric pits (*arrows*) and the increased thickness of the **muscularis externa** (ME) of the stomach compared with that of the esophagus. The outermost tunic of the esophagus inferior to the diaphragm is a **serosa** (Se) rather than an adventitia. The *boxed area* is presented at a higher magnification in Figure 1 of the next plate.

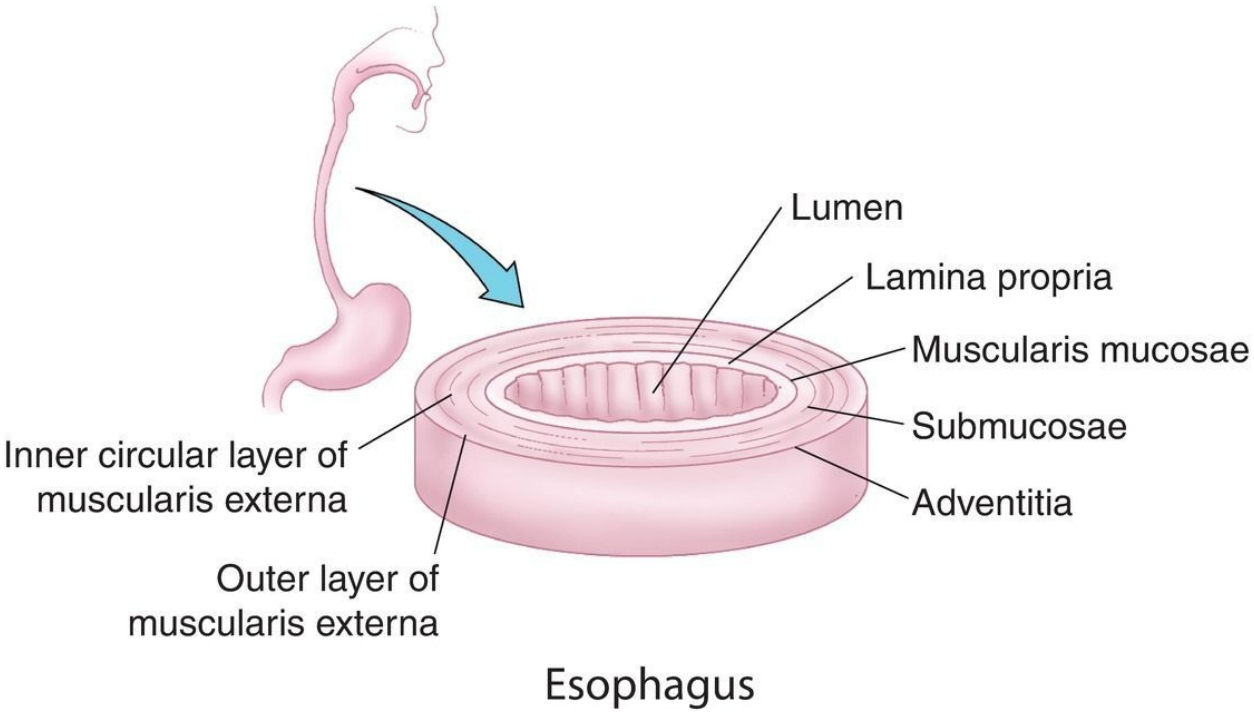

KEY

Ad	adventitia	**EP**	epithelium	**MM**	muscularis mucosae
BV	blood vessels	**Es**	esophagus	**N**	nucleus
CE	simple columnar epithelium	**IC**	inner circular muscle	**OL**	outer longitudinal muscle
CS	cardiac stomach	**L**	lumen	**SE**	stratified squamous epithelium
CT	connective tissue	**LP**	lamina propria	**Se**	serosa
EG	esophageal glands proper	**LV**	lymph vessels	**Sm**	submucosa
		M	mucosa		
		ME	muscularis externa		

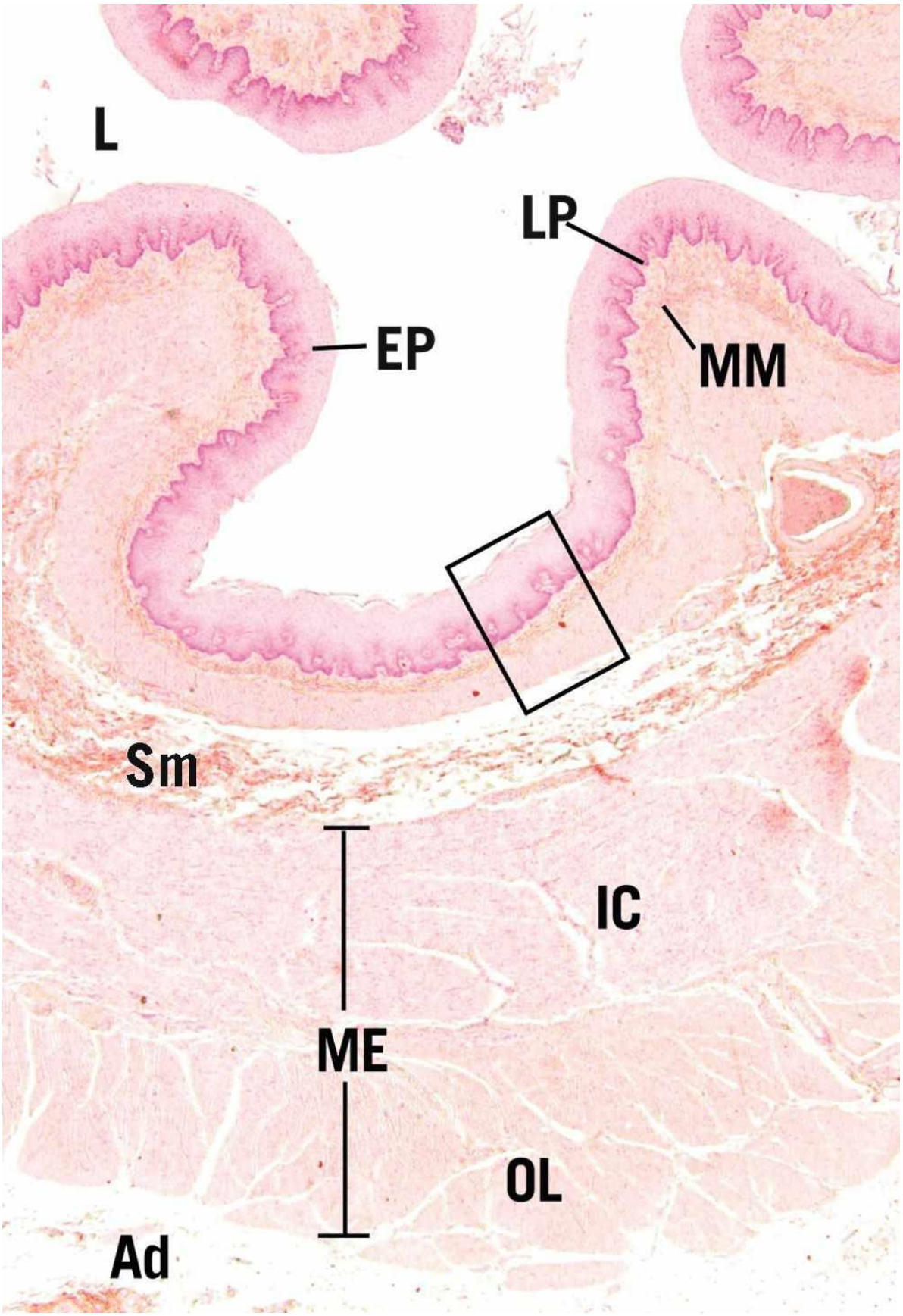
L
LP
EP
MM
Sm
IC
ME
OL
Ad

FIGURE 1

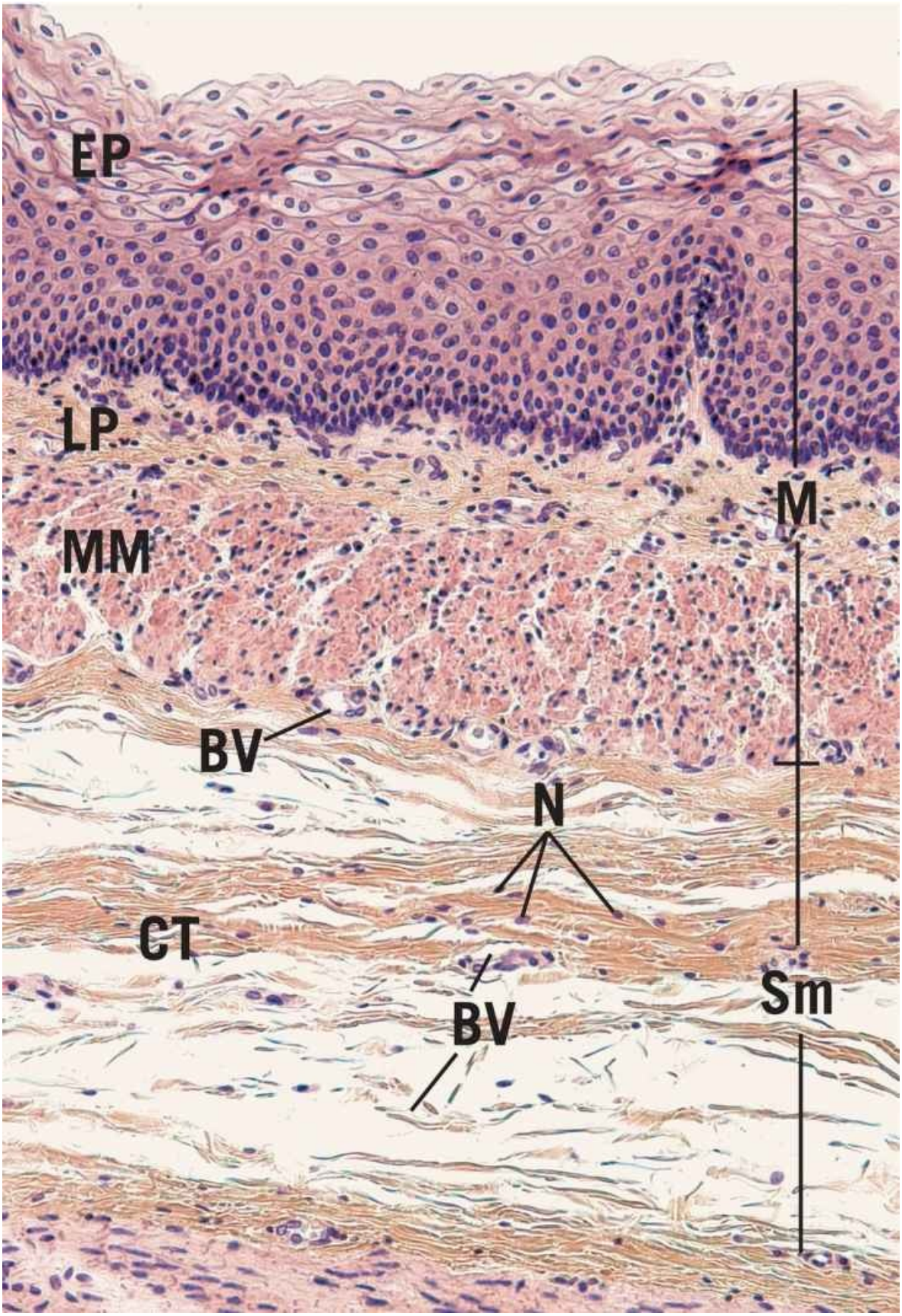
EP
LP
MM
M
BV
N
CT
BV
Sm

FIGURE 2

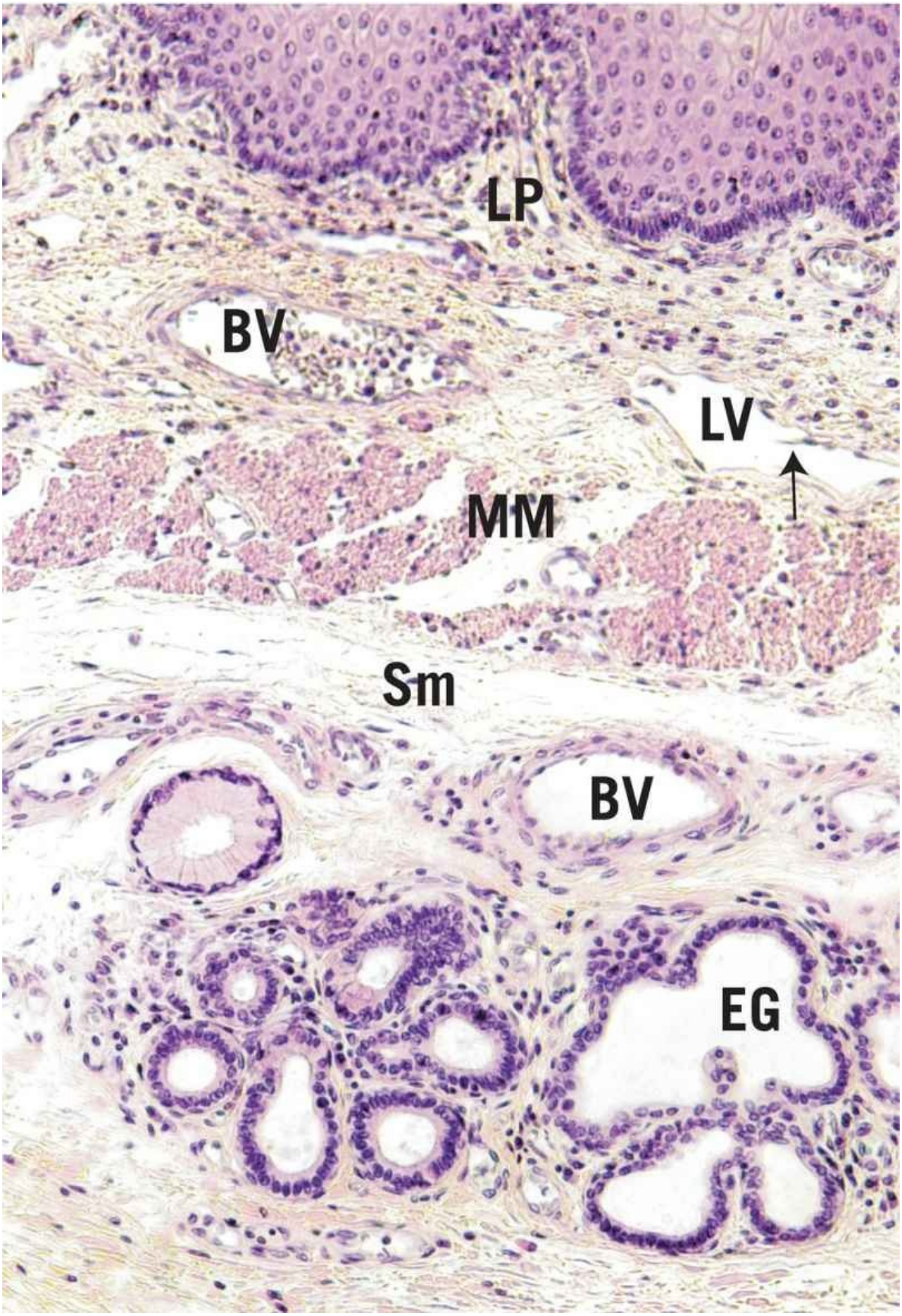
LP
BV
LV
MM
Sm
BV
EG

FIGURE 3

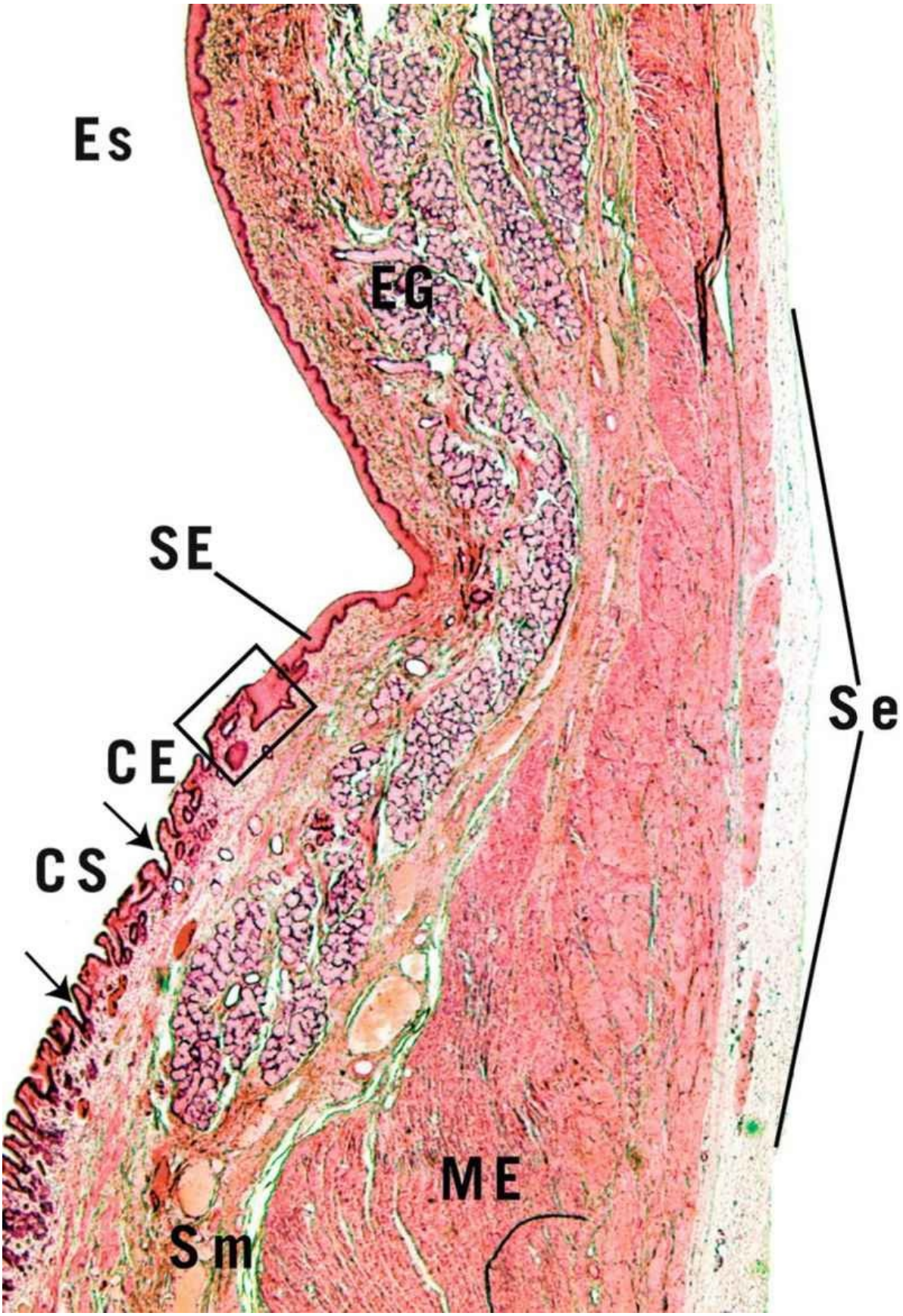
Es
EG
SE
Se
CE
CS
ME
Sm

FIGURE 4

PLATE 14-2 Stomach

FIGURE 1 Esophagogastric junction. l.s. Dog. Paraffin section. ×132.

This photomicrograph is a higher magnification of the *boxed region* of Figure 4, Plate 14-1. The **stratified squamous epithelium** (SE) of the esophagus is replaced by the **simple columnar epithelium** (CE) of the stomach in a very abrupt fashion (*arrow*). The **lamina propria** (LP) displays **gastric pits** (GP), lined by the typical mucus-secreting **surface lining cells** (SC), characteristic of the stomach. The structure labeled with an *asterisk* is not a lymphatic nodule but is a more or less tangential section through the esophageal epithelium. Note the presence of the **muscularis mucosae** (MM).

FIGURE 2 Fundic stomach. l.s. Paraffin section. ×14.

The fundic region presents all of the characteristics of the stomach, as demonstrated by this low-power photomicrograph. The **lumen** (L) is lined by a simple columnar epithelium, deep to which is the **lamina propria** (LP), housing numerous **gastric glands** (GG). Each gland opens into the base of a **gastric pit** (GP). The **muscularis mucosae** (MM) separate the lamina propria from the **submucosa** (Sm), a richly **vascularized** (BV) connective tissue, thrown into folds (rugae) in the empty stomach. The **muscularis externa** (ME) is composed of three poorly defined layers of smooth muscle: **innermost oblique** (IO), **middle circular** (MC), and **outer longitudinal** (OL). Serosa (*arrow*) forms the outermost tunic of the stomach. A region similar to the *boxed area* is presented at a higher magnification in Figure 3.

FIGURE 3 Fundic stomach. x.s. Dog. Paraffin section. ×132.

This photomicrograph presents a higher magnification of a region similar to the

boxed area of Figure 2. The mucosa of the fundic stomach displays numerous **gastric pits** (GP) that are lined by a simple columnar epithelium, consisting mostly of mucus-producing **surface lining** (surface mucous) **cells** (SC). The base of each pit accepts the isthmus of two to four **fundic glands** (FG). Although fundic glands are composed of several cell types, only two, **parietal cells** (PC) and **chief cells** (CC), are readily distinguishable in this preparation. The **lamina propria** (LP) is richly **vascularized** (BV). Note the **muscularis mucosae** (MM) beneath the lamina propria. A region similar to the *boxed area* is presented at a higher magnification in Figure 4.

FIGURE 4 Fundic glands. x.s. Paraffin section. ×540.

This photomicrograph presents a higher magnification of a region similar to the *boxed area* of Figure 3. The **lumina** (L) of several glands can be recognized. Note that **chief cells** (CC) are granular in appearance and are much smaller than the round, plate-like **parietal cells** (PC). Parietal cells, as their name implies, are located at the periphery of the gland. Slender **connective tissue elements** (CT), housing blood vessels, occupy the narrow spaces between the closely packed glands.

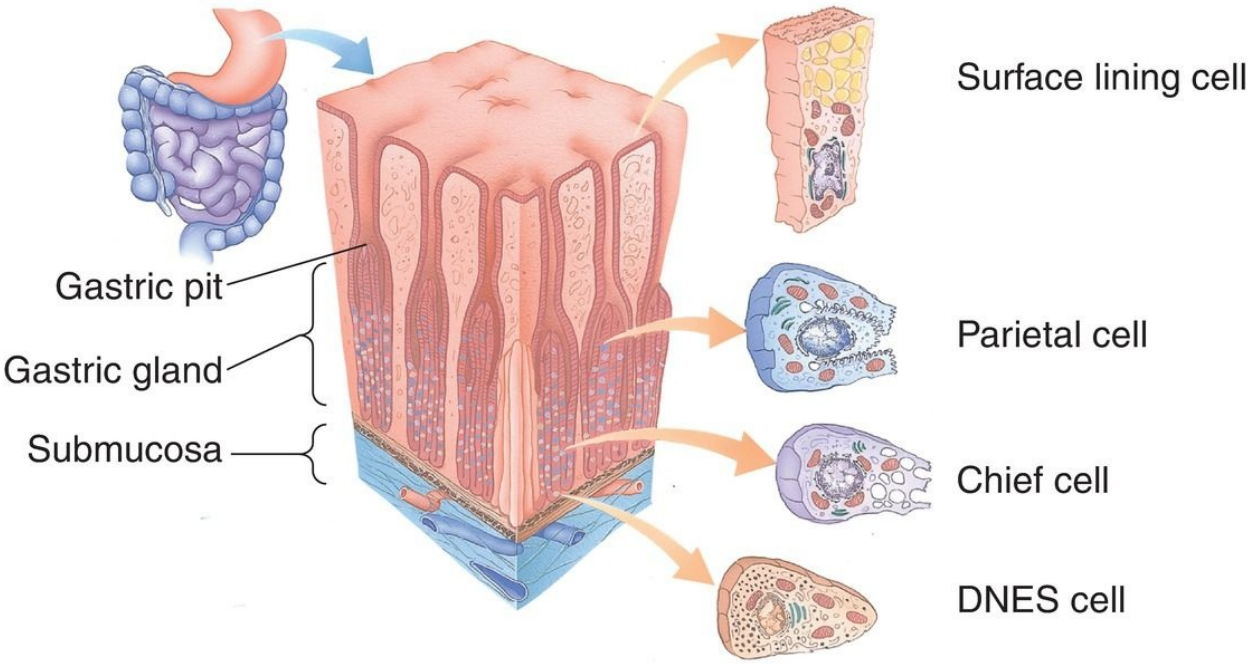

KEY

BV	blood vessels	**IO**	innermost oblique muscle	**OL**	outer longitudinal muscle
CC	chief cells	**L**	lumen	**PC**	parietal cells
CE	columnar epithelium	**LP**	lamina propria	**SC**	surface lining cells
CT	connective tissue	**ME**	muscularis externa	**SE**	stratified squamous epithelium
FG	fundic glands	**MC**	middle circular muscle		
GG	gastric glands	**MM**	muscularis mucosae	**Sm**	submucosa
GP	gastric pits				

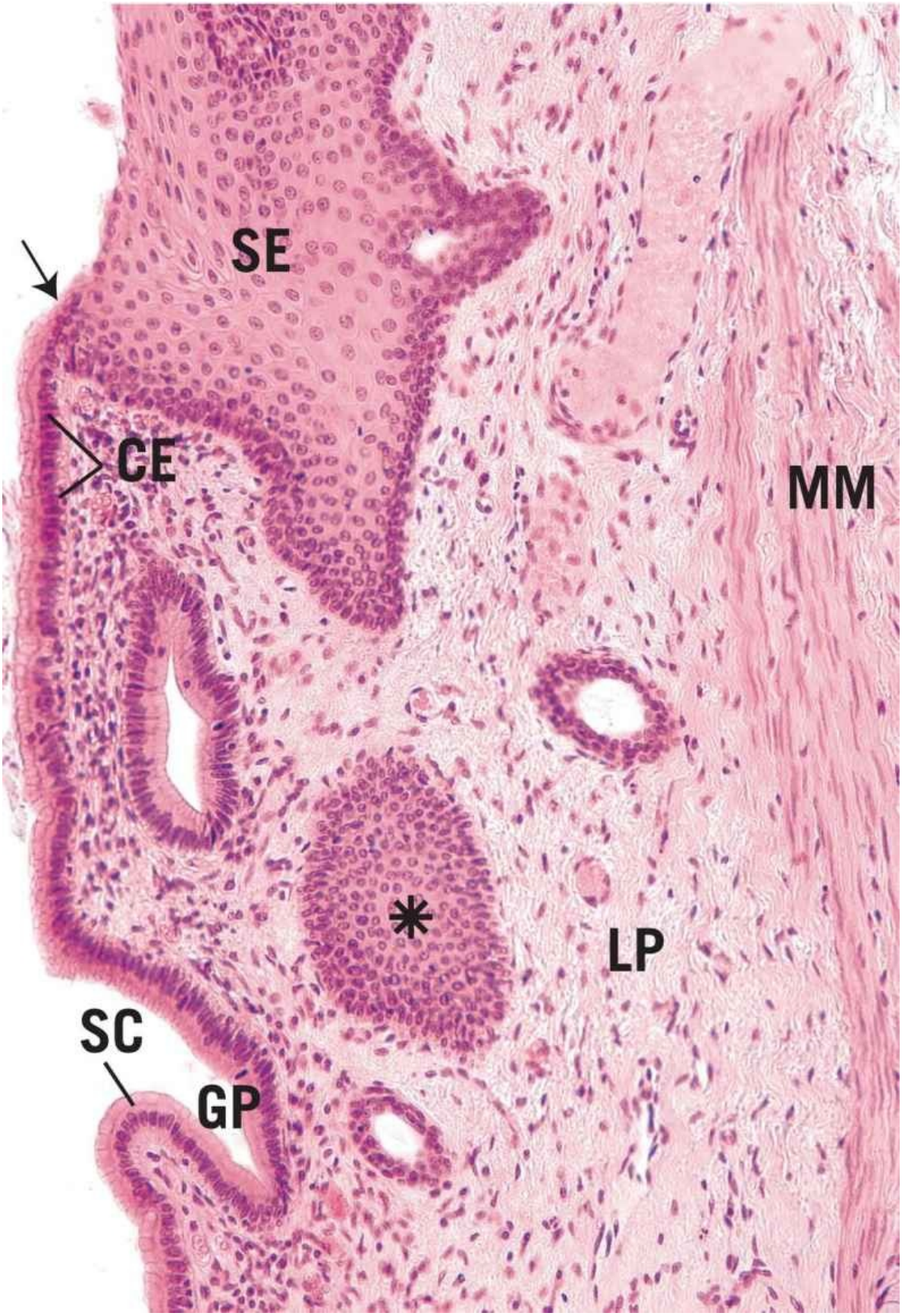
SE
CE
MM
LP
SC
GP

FIGURE 1

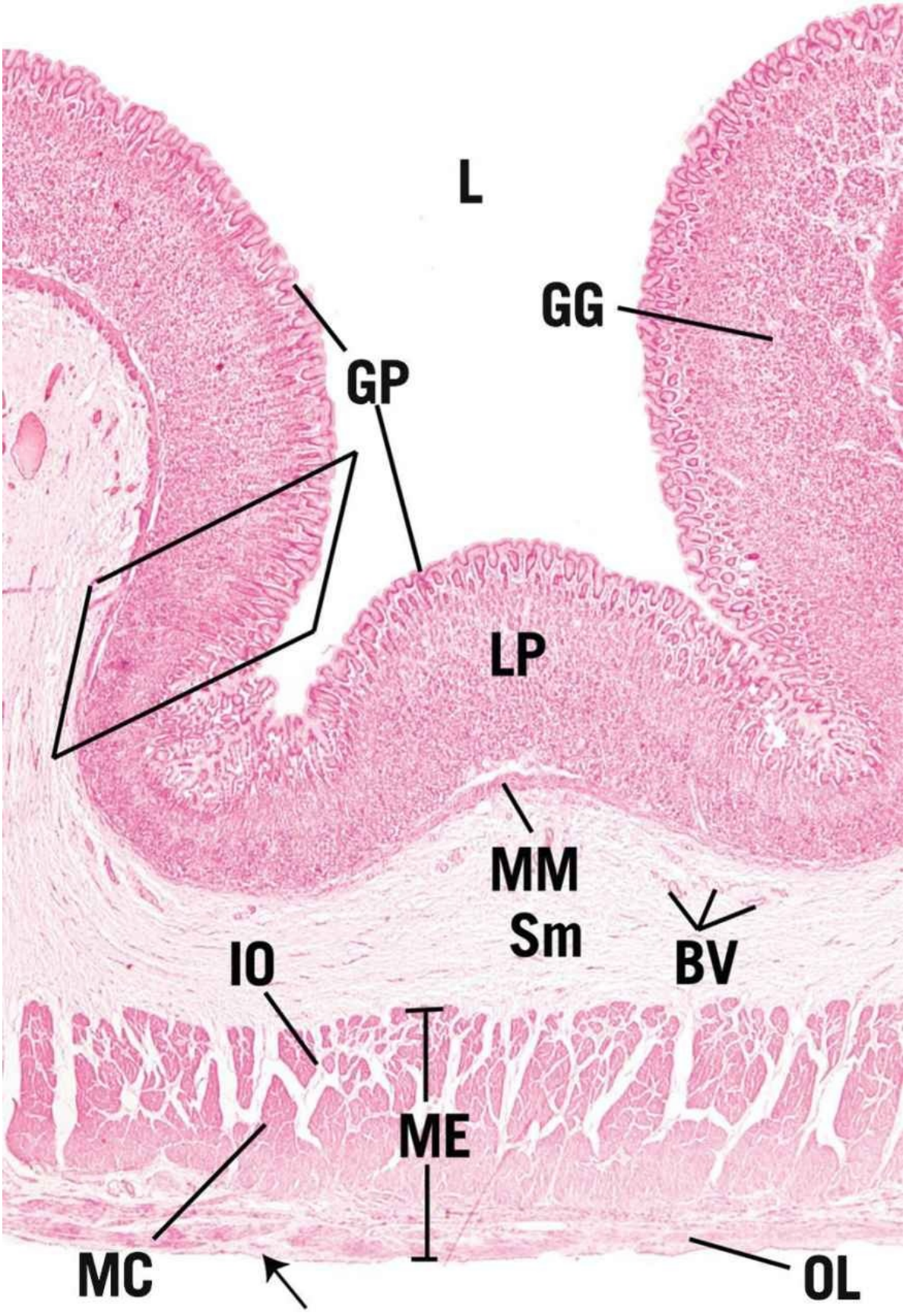
L
GG
GP
LP
MM
Sm
BV
IO
ME
MC
OL

FIGURE 2

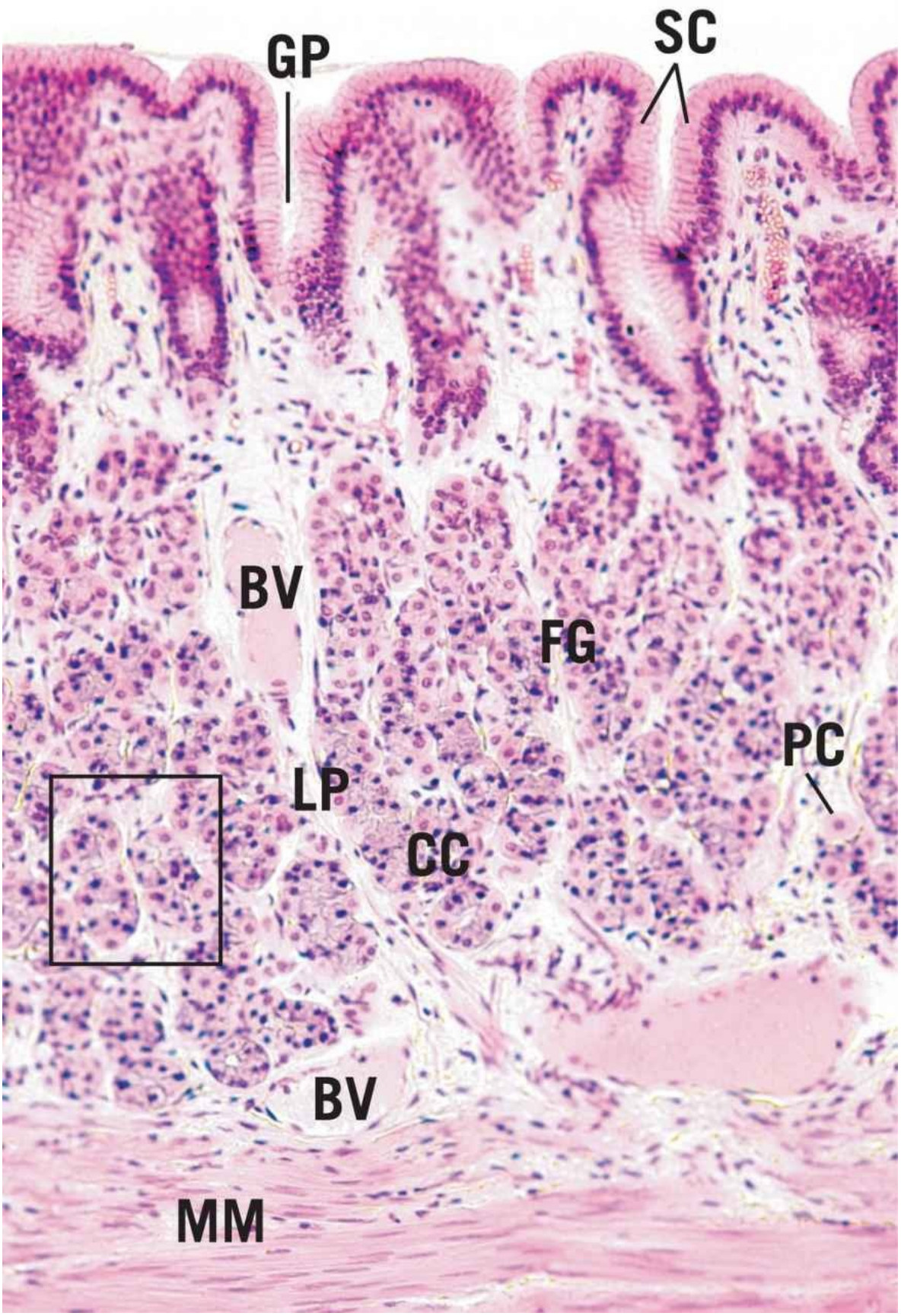
GP
SC
BV
FG
PC
LP
CC
BV
MM

FIGURE 3

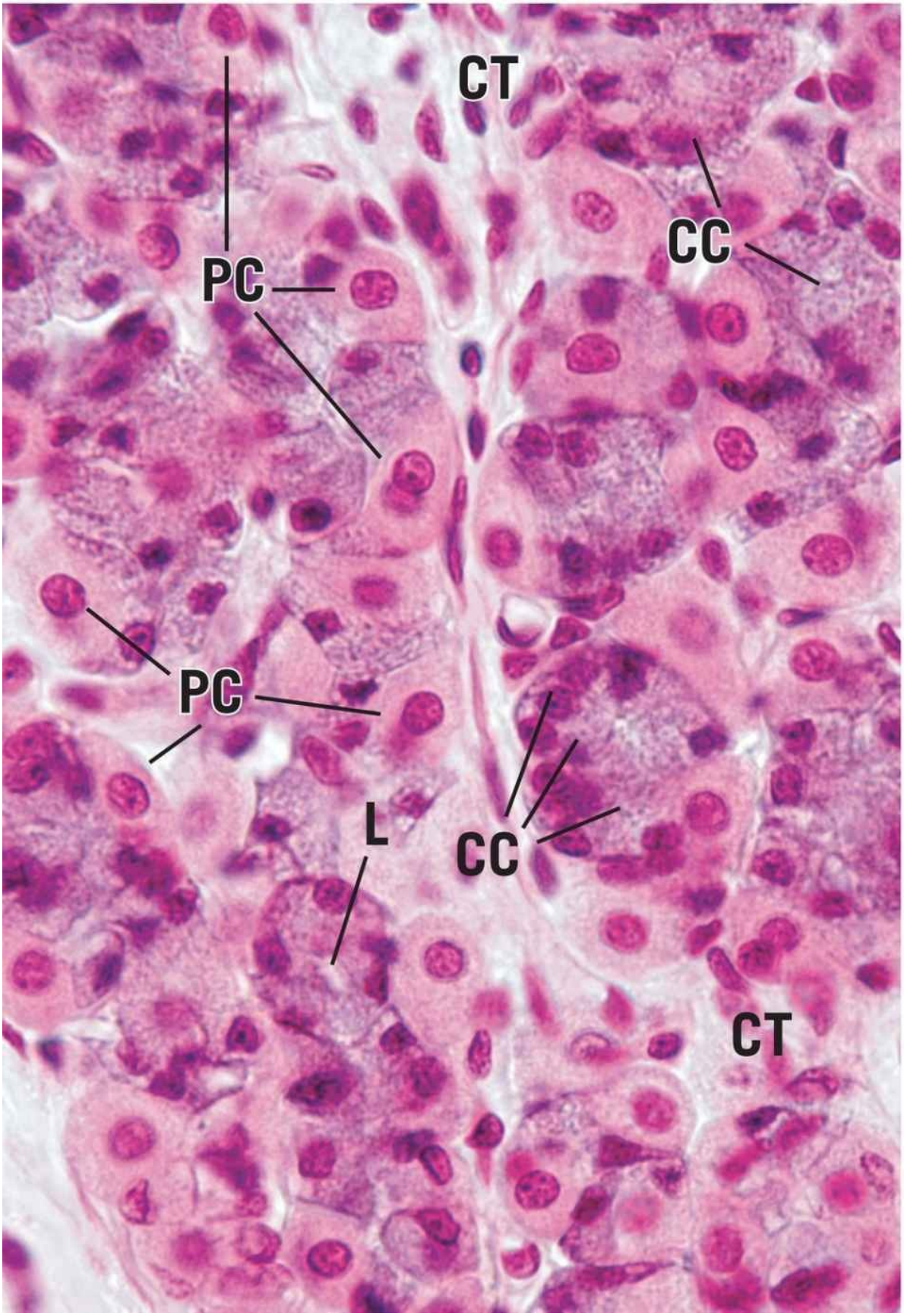
CT
CC
PC
PC
L
CC
CT

FIGURE 4

PLATE 14-3 Stomach

FIGURE 1 Fundic stomach. x.s. Monkey. Plastic section. ×270.

The **gastric pits** (GP) of the fundic stomach are lined mostly by mucus-producing **surface lining cells** (SC). Each gastric pit receives two to four fundic glands, simple tubular structures that are subdivided into three regions: isthmus, neck, and base. The isthmus opens directly into the gastric pit and is composed of **regenerative cells** (Ic), which are responsible for the renewal of the lining of the gastric mucosa, **surface lining cells** (SC), and **parietal cells** (PC). The neck and base of these glands are presented in Figure 2.

FIGURE 2 Fundic gland. Stomach. x.s. Monkey. Plastic section. ×270.

The **neck** (n) and **base** (b) of the fundic gland both contain the large, plate-shaped **parietal cells** (PC). The neck also possesses a few immature cells as well as **mucous neck cells** (Mn), which manufacture a mucous substance. The base of the fundic glands contains numerous acid-manufacturing **parietal cells** (PC) and **chief cells** (CC), which produce digestive enzymes. Note that the lamina propria is tightly packed with glands and that the intervening **connective tissue** (CT) is flimsy. The bases of these glands extend to the **muscularis mucosae** (MM).

FIGURE 3 Pyloric gland. Stomach. x.s. Monkey. Plastic section. ×132.

The mucosa of the pyloric region of the stomach presents **gastric pits** (GP) that are deeper than those of the cardiac or fundic regions. The deep aspects of these pits are coiled (*arrows*). As in the other regions of the stomach, the **epithelium** (Ep) is simple columnar, consisting mainly of **surface lining cells** (SC). Note

that the **lamina propria** (LP) is loosely packed with **pyloric glands** (PG) and that considerable **connective tissue** (CT) is present. The pyloric glands are composed mainly of **mucous cells** (mc). Observe the two muscle layers of the **muscularis mucosae** (MM). A region similar to the *boxed area* is presented in Figure 4.

FIGURE 4 Pyloric gland. Stomach. x.s. Human. Paraffin section. ×270.

This is a photomicrograph of a region similar to the *boxed area* of Figure 3. The simple columnar **epithelium** (Ep) of the **gastric pit** is composed mostly of surface lining cells. These pits are not only much deeper than those of the fundic or cardiac regions but are also somewhat coiled (*arrow*), as are the **pyloric glands** (PG), which empty into the base of the pits. These glands are populated by **mucus-secreting cells** (mc) similar to mucous neck cells, whose **nuclei** (N) are flattened against the basal cell membrane. Note that the glands are not closely packed and that the **lamina propria** (LP) is very cellular and possesses a rich **vascular supply** (BV).

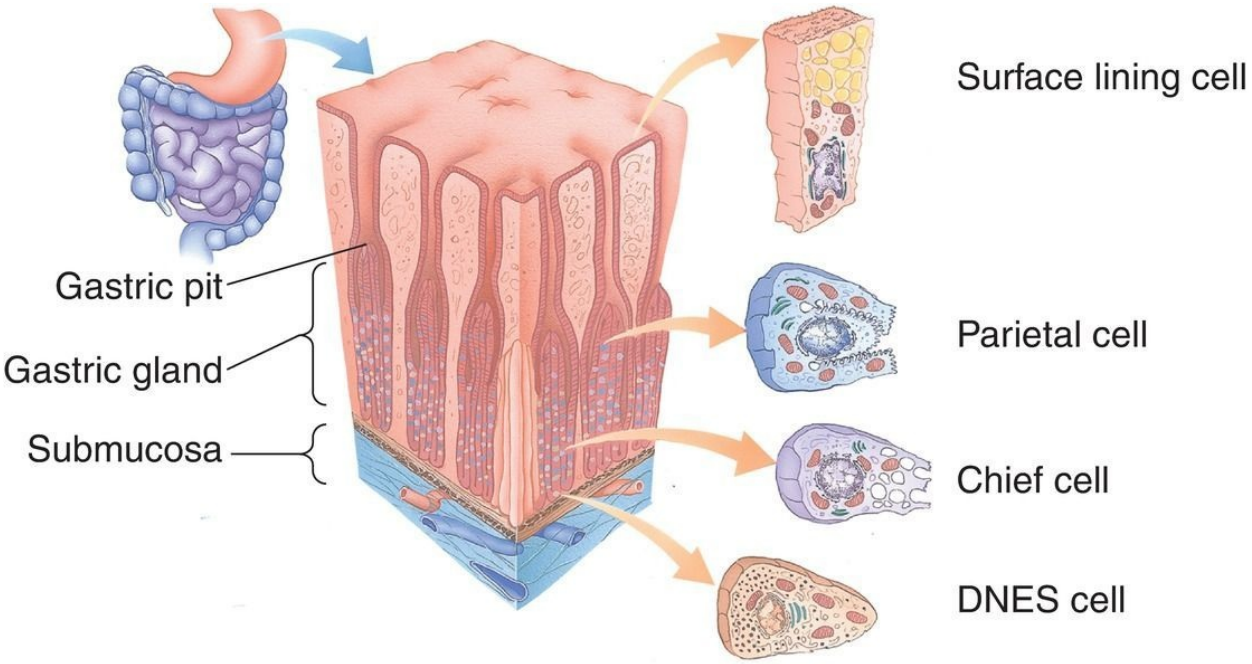

KEY

b	base	**lc**	regenerative cells	**n**	neck
BV	blood vessels	**LP**	lamina propria	**PC**	parietal cells
CC	chief cells	**mc**	mucous cells	**PG**	pyloric glands
CT	connective tissue	**MM**	muscularis mucosae	**SC**	surface lining cells
EP	epithelium	**Mn**	mucous neck cell		
GP	gastric pits	**N**	nucleus		

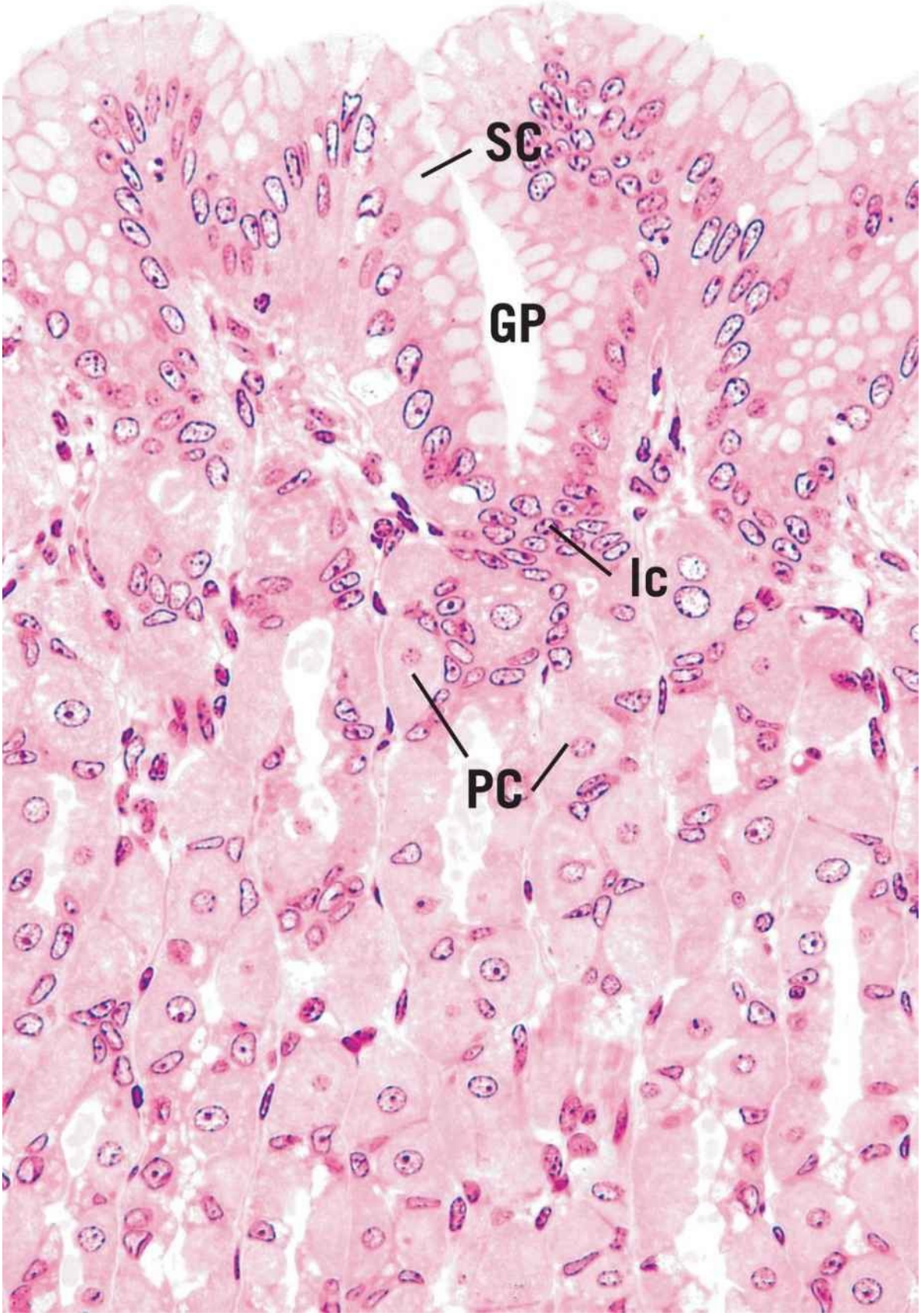
SC
GP
Ic
PC

FIGURE 1

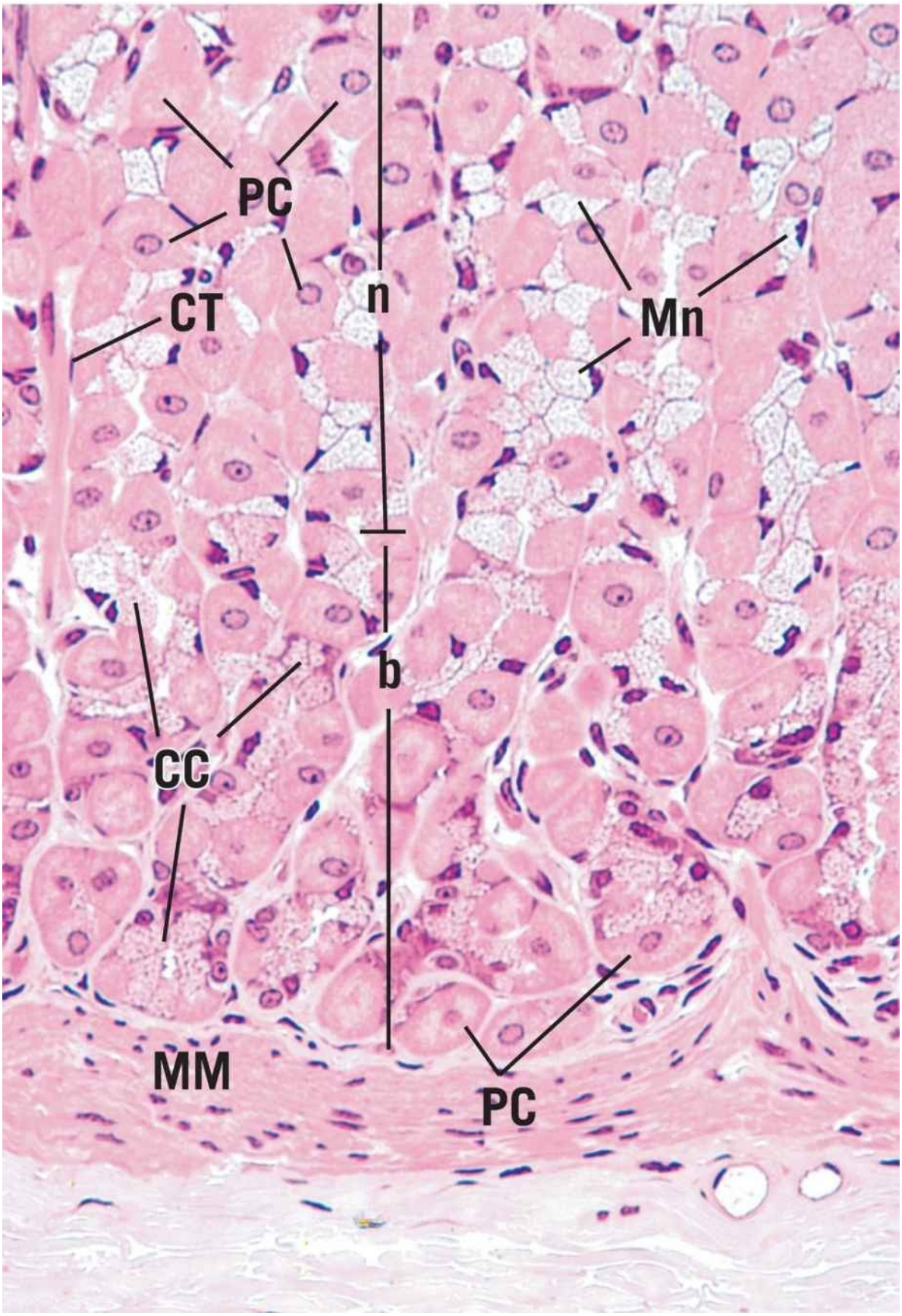
PC
CT
n
Mn
b
CC
MM
PC

FIGURE 2

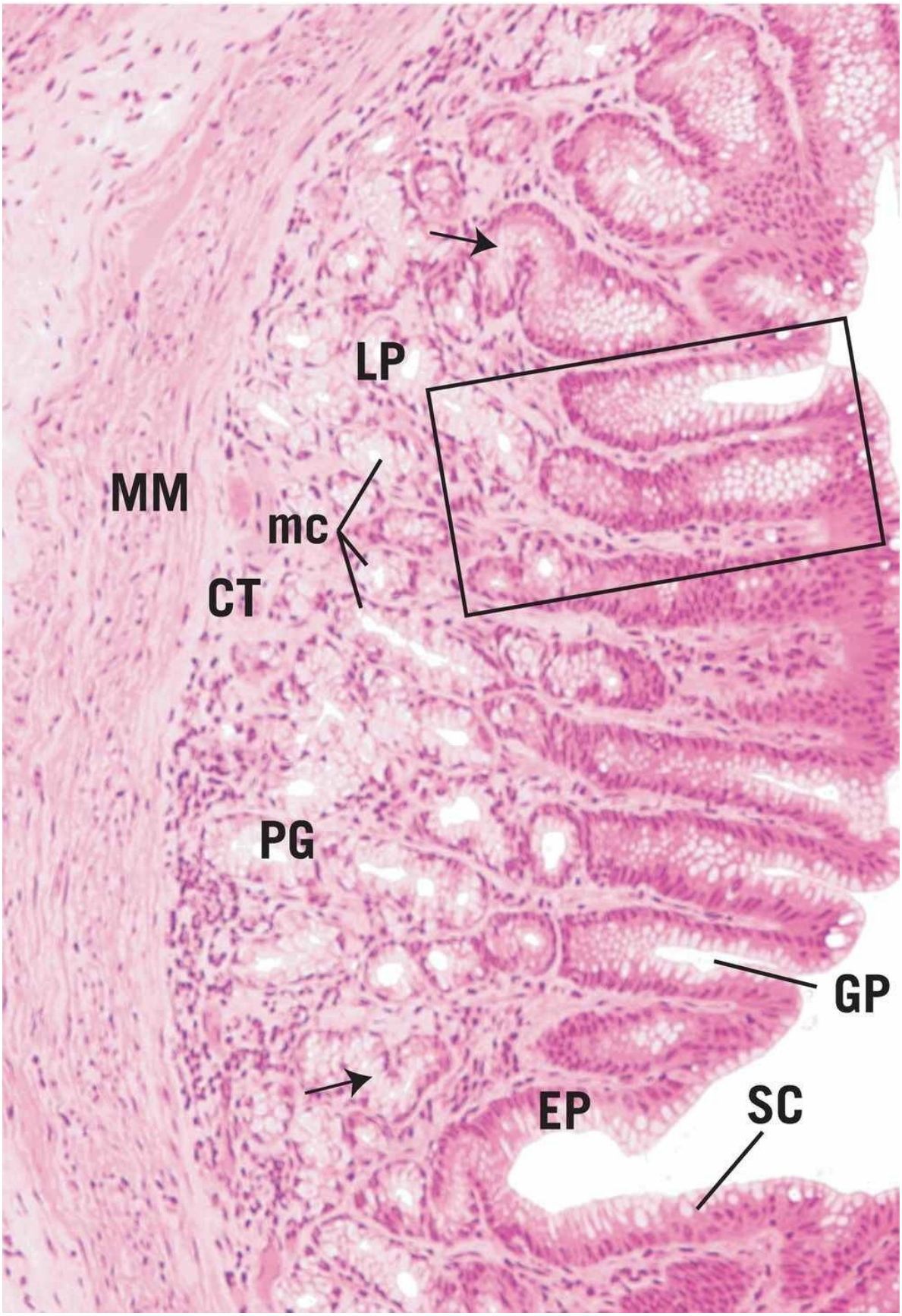
LP
MM
mc
CT
PG
GP
EP
SC

FIGURE 3

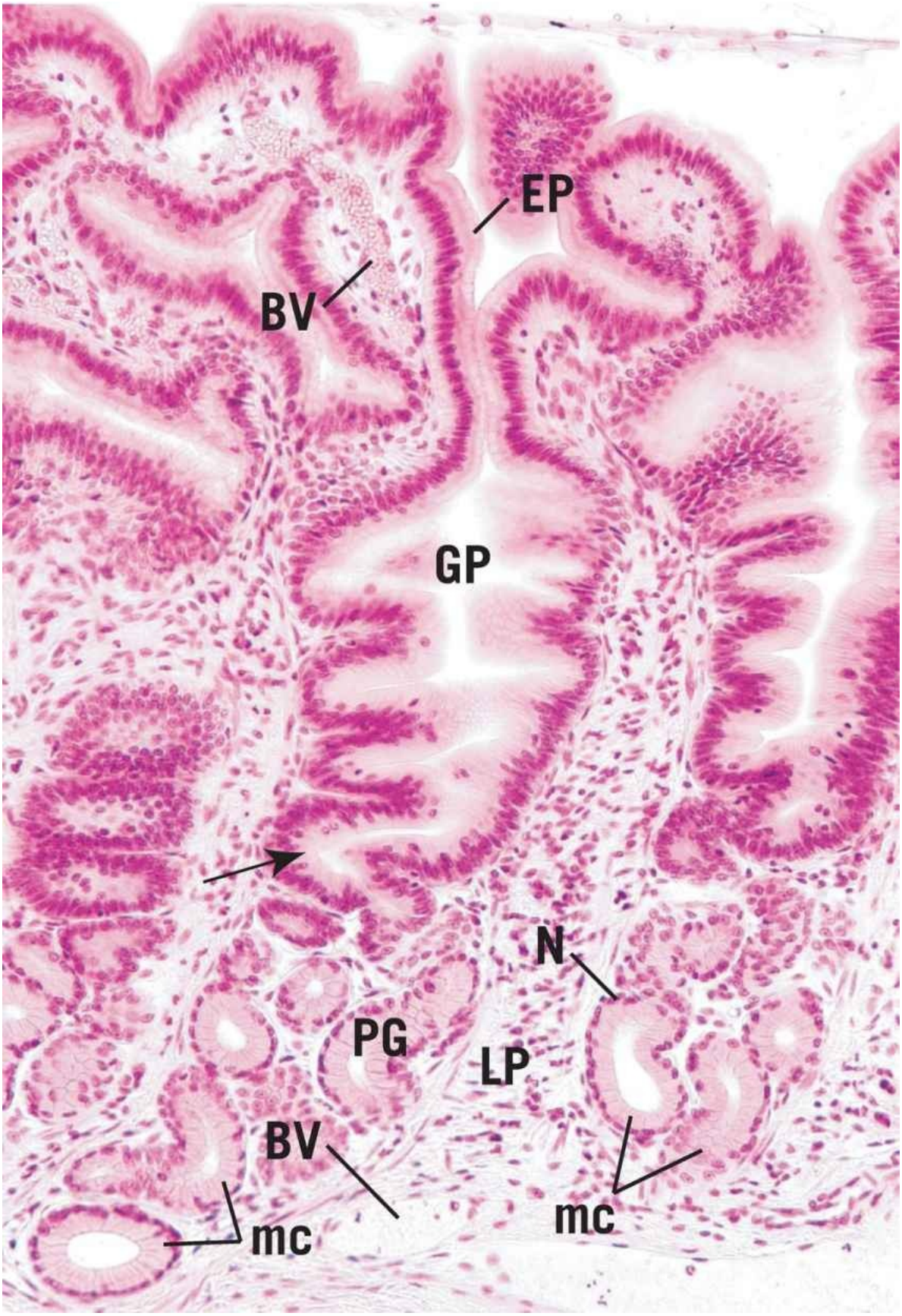
EP
BV
GP
N
PG
LP
BV
mc
mc

FIGURE 4

PLATE 14-4 Duodenum

FIGURE 1a Duodenum. l.s. Monkey. Plastic section. Montage. ×132.

The lamina propria of the duodenum possesses finger-like evaginations known as **villi** (V), which project into the **lumen** (L). The villi are covered by **surface absorptive cells** (SA), a simple columnar type of epithelium with a brush border. Interspersed among these surface absorptive cells are **goblet cells** (GC) as well as occasional APUD cells. The **connective tissue** (CT) core (lamina propria) of the villus is composed of lymphoid and other cellular elements whose nuclei stain very intensely. Blood vessels also abound in the lamina propria, as do large, blindly ending lymphatic channels known as **lacteals** (l), recognizable by their large size and lack of red blood cells. Frequently, these lacteals are collapsed. The deeper aspect of the lamina propria houses glands, the **crypts of Lieberkühn** (CL). These simple tubular glands deliver their secretions into the intervillar spaces. The bases of these crypts reach the **muscularis mucosae** (MM), composed of inner circular and outer longitudinal layers of smooth muscle. Deep to this muscle layer is the submucosa, which, in the duodenum, is occupied by compound tubular **glands of Brunner** (GB). These glands deliver their mucous secretion via **ducts** (D), which pierce the muscularis mucosae, into the crypts of Lieberkühn. A region similar to the *boxed area* is presented at a higher magnification in Figure 1b. Figure 2 is the continuation of this montage (compare *asterisks*)

FIGURE 1b Epithelium and core of villus. Monkey. Plastic section. ×540.

This higher magnification of a region similar to the *boxed area* presents the epithelium and part of the connective tissue core of a villus. Note that the **surface absorptive cells** (SA) display a **brush border** (BB), terminal bars (*arrow*), and **goblet cells** (GC). Although APUD cells are also present, they

constitute only a small percentage of the cell population. The **lamina propria** (LP) core of the villus is highly cellular, housing **lymphoid cells** (LC), **smooth muscle cells** (SM), mast cells, **macrophages** (Ma), and fibroblasts, among others.

FIGURE 2 Duodenum. l.s. Monkey. Plastic section. ×132.

This photomicrograph is a continuation of the montage presented in Figure 1a (compare *asterisks*). Note that the **submucosa** (Sm), occupied by **glands of Brunner** (GB), is a **vascular** structure (BV) and also houses Meissner's submucosal plexus. The submucosa extends to the **muscularis externa** (ME), composed of an **inner circular** (IC) and **outer longitudinal** (OL) smooth muscle layer. Note the presence of **Auerbach's myenteric plexus** (AP) between these two muscle layers. The duodenum, in part, is covered by a **serosa** (Se), whose mesothelium provides this organ with a smooth, moist surface.

FIGURE 3a Duodenum. x.s. Monkey. Plastic section. ×540.

The base of the crypt of Lieberkühn displays the several types of cells that compose this gland. **Paneth cells** (Pc) are readily recognizable due to the large granules in their apical cytoplasm. **DNES cells** (APD) are clear cells with fine granules usually located basally. **Goblet cells** (GC), **columnar cells** (Cc), and **stem cells** (Sc) constitute the remaining cell population.

FIGURE 3b Duodenum. x.s. Monkey. Plastic section. ×540.

The submucosa of the intestinal tract displays small parasympathetic ganglia, Meissner's submucosal plexus. Note the large **postganglionic cell bodies** (PB) surrounded by elements of **connective tissue** (CT).

KEY

AP	Auerbach's plexus	**IC**	inner circular muscle	**PB**	postganglionic cell body
APD	DNES cell	**I**	lacteal	**Pc**	Paneth cell
BB	brush border	**L**	lumen	**SA**	surface absorptive cell
BV	blood vessels	**LC**	lymphoid cell	**Sc**	stem cell
Cc	columnar cell	**LP**	lamina propria	**Se**	serosa
CL	crypts of Lieberkühn	**Ma**	macrophage	**Sm**	submucosa
CT	connective tissue	**ME**	muscularis externa	**SM**	smooth muscle cell
D	duct	**MM**	muscularis mucosae	**V**	villi
GB	glands of Brunner	**OL**	outer longitudinal muscle		
GC	goblet cell				

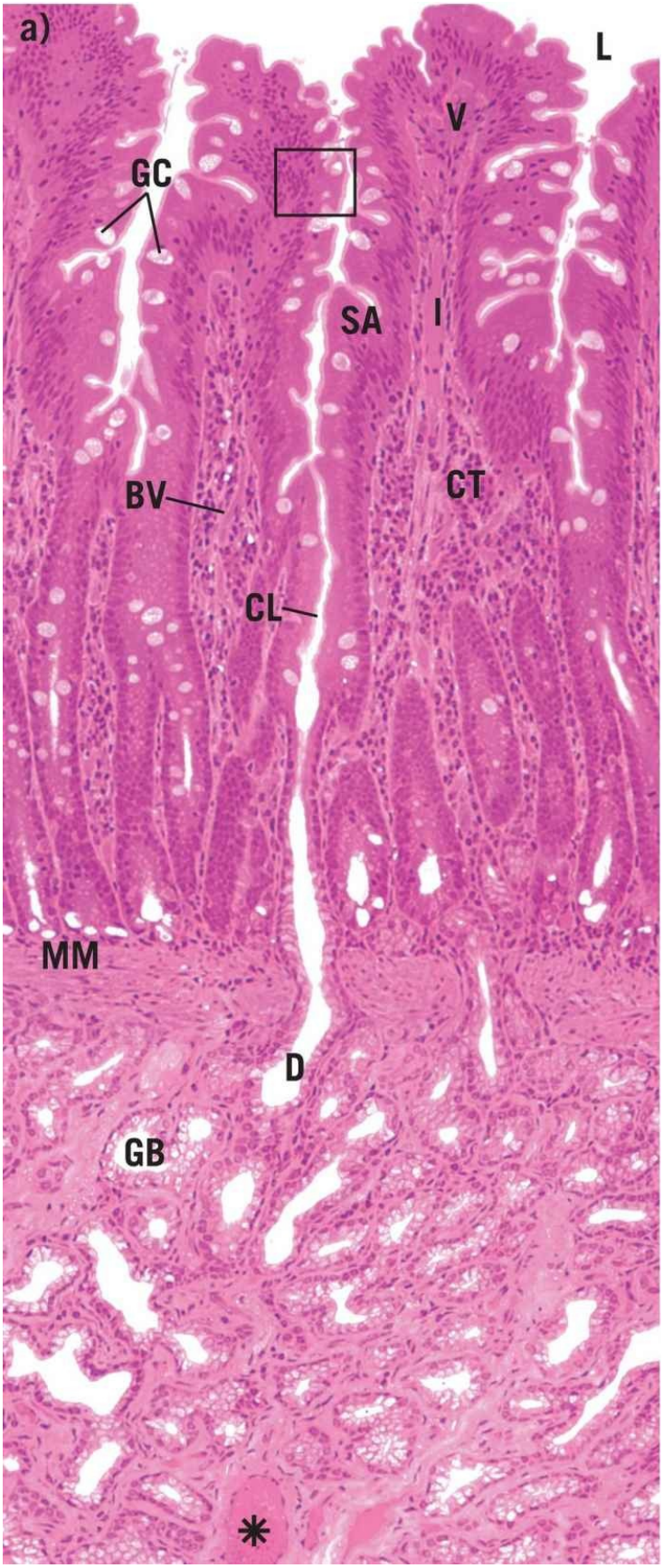
a)
L
V
GC
SA
I
BV
CT
CL
MM
D
GB
*

FIGURE 1a

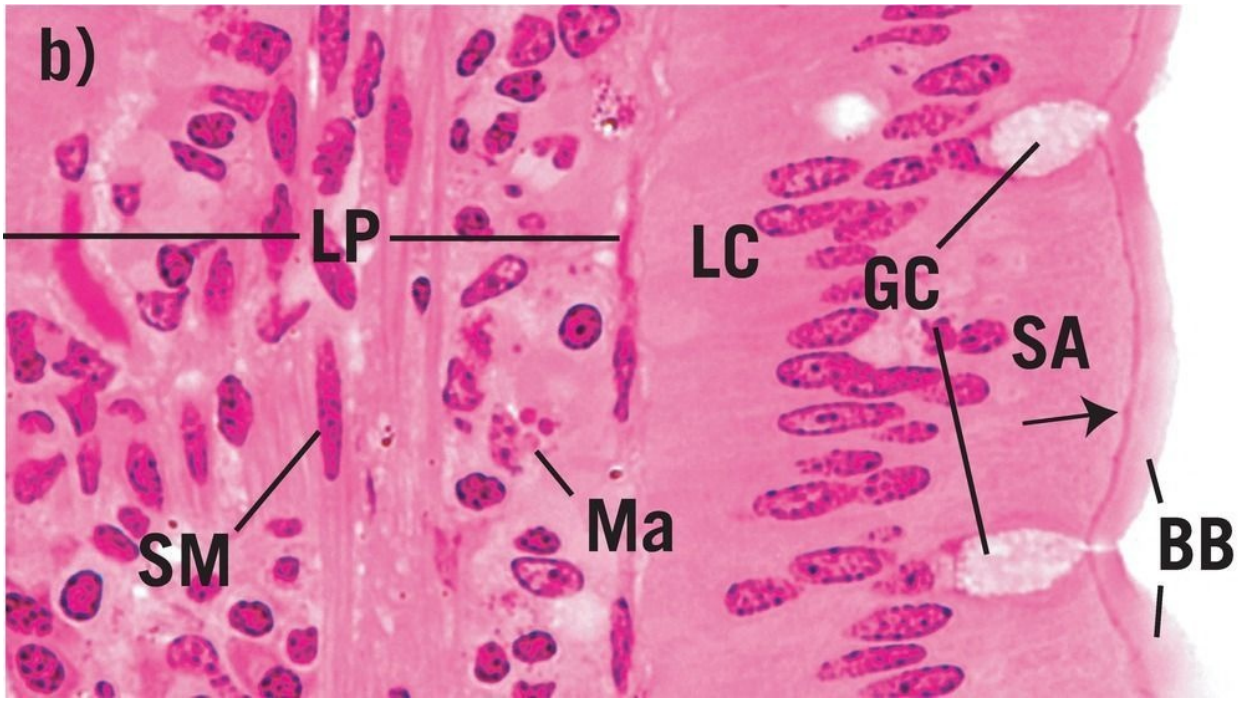

FIGURE 1b

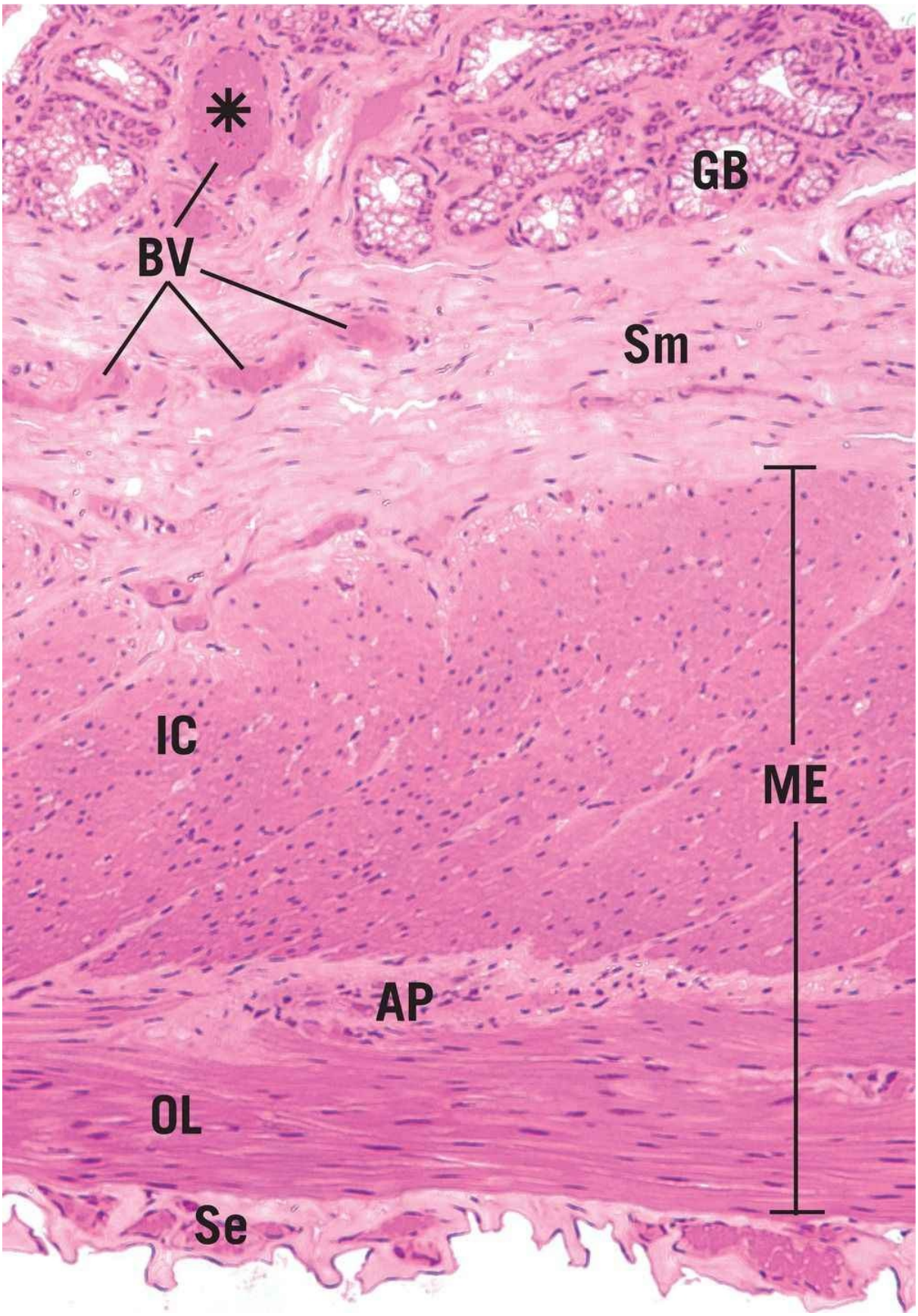
*
GB
BV
Sm
IC
ME
AP
OL
Se

FIGURE 2

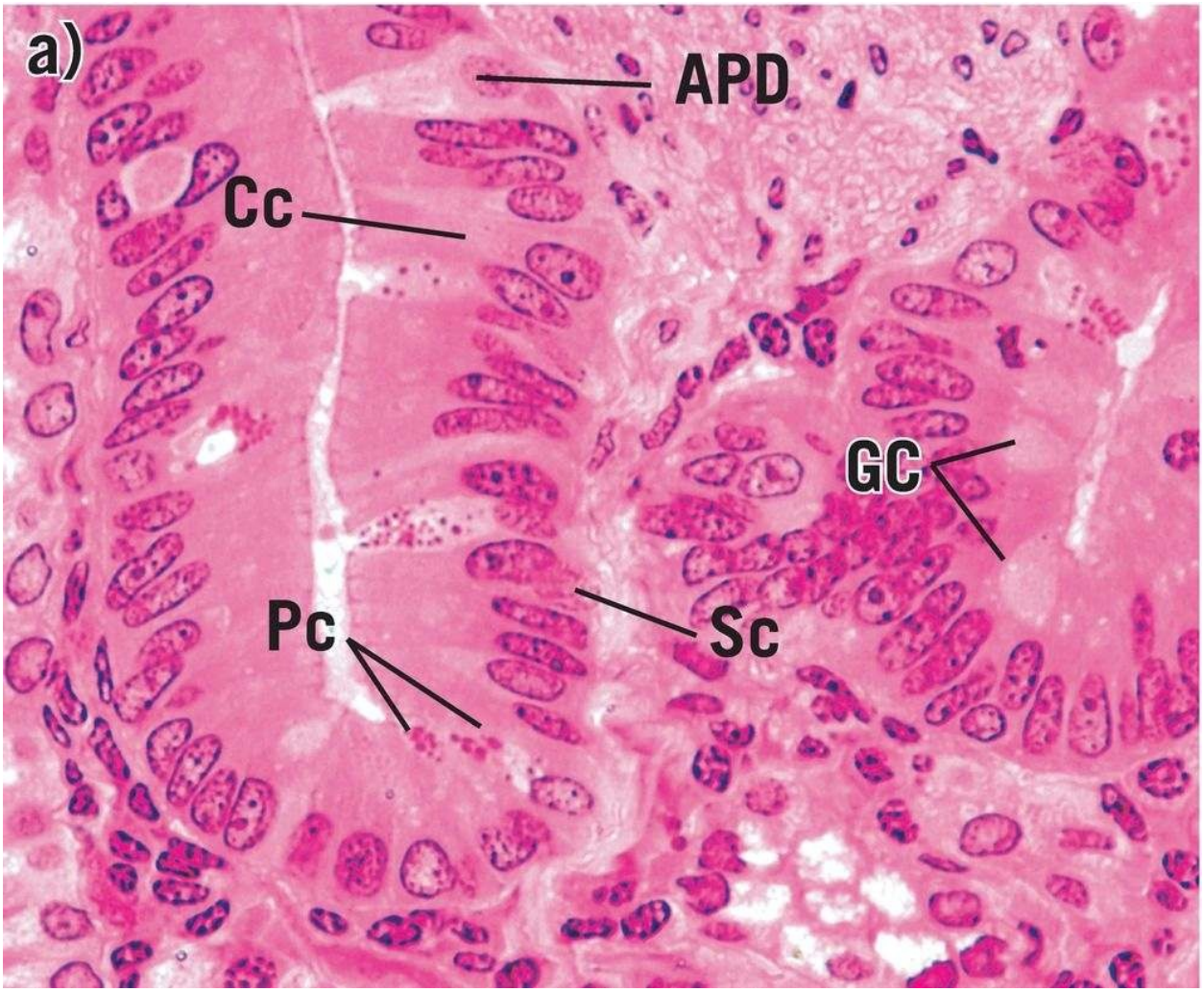

FIGURE 3a

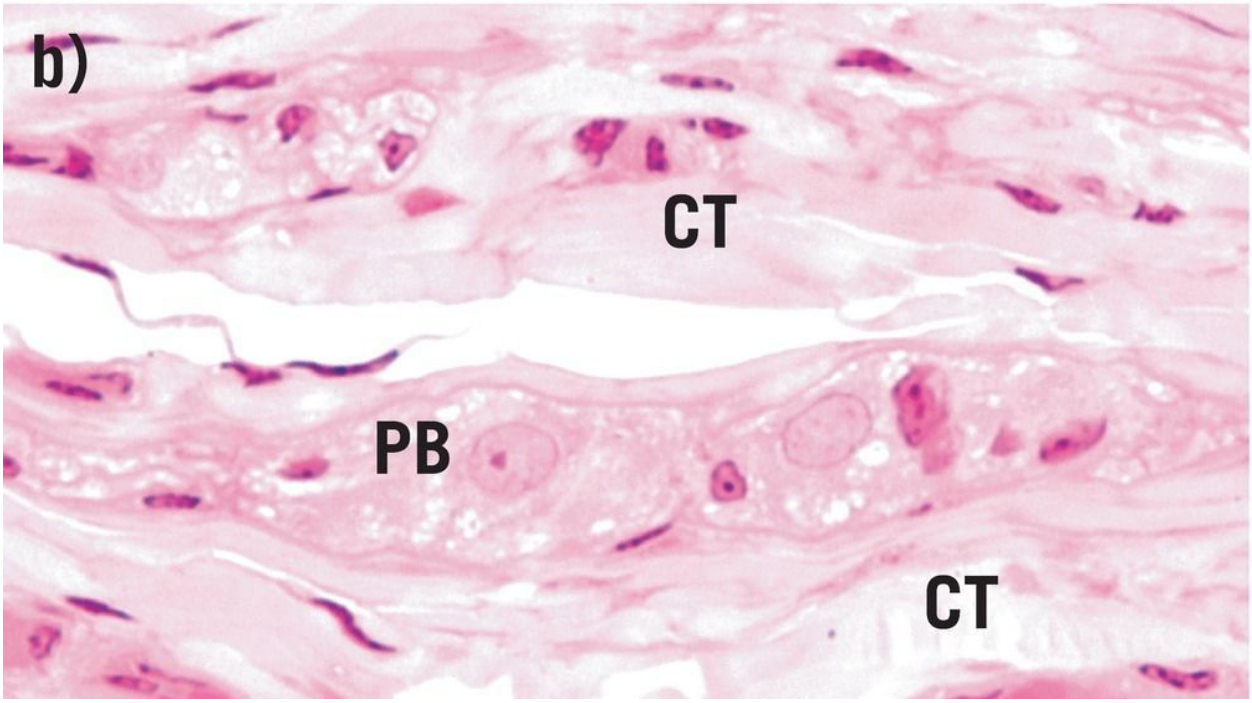

FIGURE 3b

PLATE 14-5 Jejunum, Ileum

FIGURE 1 Jejunum. x.s. Monkey. Plastic section. ×132.

The **mucosa** (M) and **submucosa** (Sm) of the jejunum are presented in this photomicrograph. The **villi** (V) of this region possess more **goblet cells** (GC) than those of the duodenum. Observe that the **crypts of Lieberkühn** (CL) open into the intervillar spaces (*arrow*) and that the lamina propria displays numerous dense nuclei, evidence of lymphatic infiltration. The flimsy **muscularis mucosae** (MM) separate the lamina propria from the submucosa. Large **blood vessels** (BV) occupy the submucosa, which is composed of a loose type of collagenous connective tissue. The **inner circular** (IC) layer of the muscularis externa is evident at the bottom of the photomicrograph. The *boxed region* is presented at a higher magnification in Figure 2.

FIGURE 2 Jejunum. x.s. Monkey. Plastic section. ×540.

This photomicrograph is a higher magnification of the *boxed area* of Figure 1. The crypts of Lieberkühn are composed of several cell types, some of which are evident in this figure. **Goblet cells** (GC) that manufacture mucus may be noted in various degrees of mucus production. Narrow **stem cells** (Sc) undergo mitotic activity (*arrowhead*), and newly formed cells reconstitute the cell population of the crypt and villus. **Paneth cells** (PC) are located at the base of crypts and may be recognized by their large granules. **DNES cells** (APD) appear as clear cells, with fine granules usually basally located. The lamina propria displays numerous **plasma cells** (PlC).

FIGURE 3 Ileum. l.s. Human. Paraffin section. ×14.

The entire wall of the ileum is presented, displaying spiral folds of the submucosa that partially encircle the lumen. These folds, known as **plicae circulares** (Pci), increase the surface area of the small intestines. Note that the lamina propria is clearly delineated from the **submucosa** (Sm) by the muscularis mucosae. The lamina propria forms numerous **villi** (V) that protrude into the **lumen** (L); glands known as **crypts of Lieberkühn** (CL) deliver their secretions into the intervillar spaces. The submucosa abuts the **inner circular** (IC) layer of smooth muscle that, in turn, is surrounded by the **outer longitudinal** (OL) smooth muscle layer of the muscularis externa. Observe the **serosa** (Se) investing the ileum. A region similar to the *boxed area* is presented at a higher magnification in Figure 4.

FIGURE 4 Ileum. x.s. Monkey. Plastic section. ×132.

This is a higher magnification of a region similar to the *boxed area* of Figure 3. Note that the **villi** (V) are covered by a simple columnar epithelium, whose cellular constituents include numerous **goblet cells** (GC). The core of the villus displays **blood vessels** (BV) as well as a large lymphatic vessel known as a **lacteal** (l). The **crypts of Lieberkühn** (CL) open into the intervillar spaces (*arrow*). The group of lymphatic nodules of the ileum are known as **Peyer's patches** (PP). *Inset a*. **Crypt of Lieberkühn. l.s. Monkey. Plastic section**. × 540. The crypts of Lieberkühn also possess **DNES cells** (APD), recognizable by their clear appearance and usually basally oriented fine granules. *Inset b*. **Crypt of Lieberkühn. l.s. Monkey. Plastic section**. × 540. The base of the crypt of

Lieberkühn displays cells with large granules. These are **Paneth cells** (PC), which produce the bacteriocidal agent lysozyme and other substances.

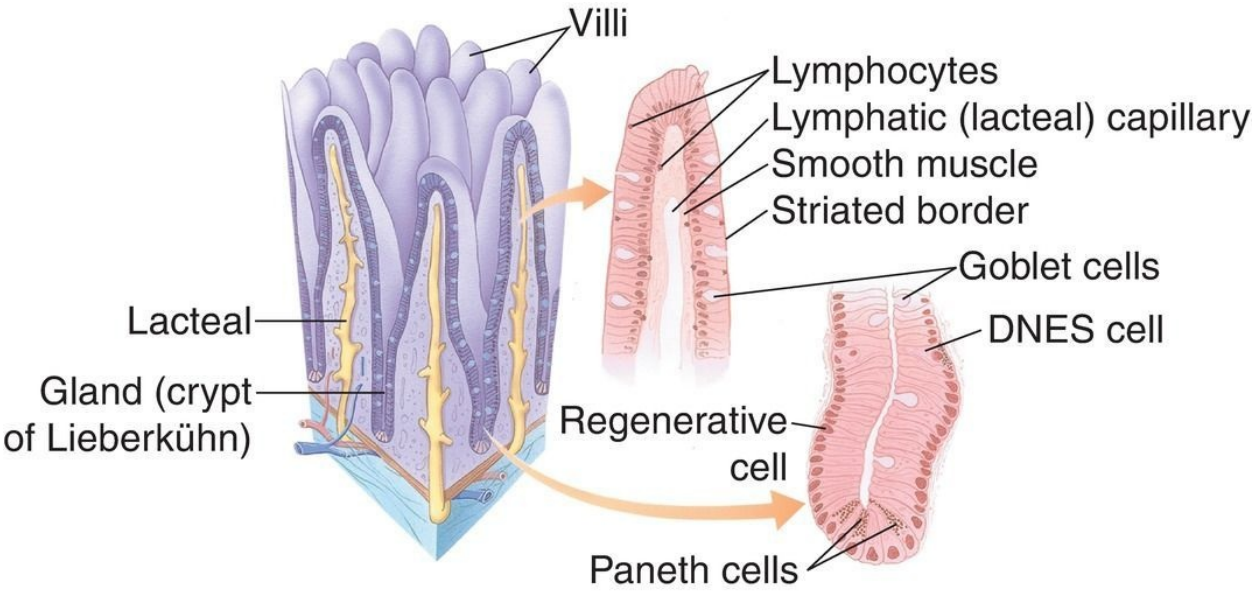

Small intestine

KEY

APD	DNES cell	**M**	mucosa	**OL**	outer longitudinal muscle
BV	blood vessels	**MM**	muscularis mucosae	**Sc**	stem cell
CL	crypts of Lieberkühn	**PC**	Paneth cell	**Se**	serosa
GC	goblet cell	**Pci**	plicae circulares	**Sm**	submucosa
IC	inner circular muscle	**PIC**	plasma cell	**V**	villi
I	lacteal	**PP**	Peyer's patch		
L	lumen				

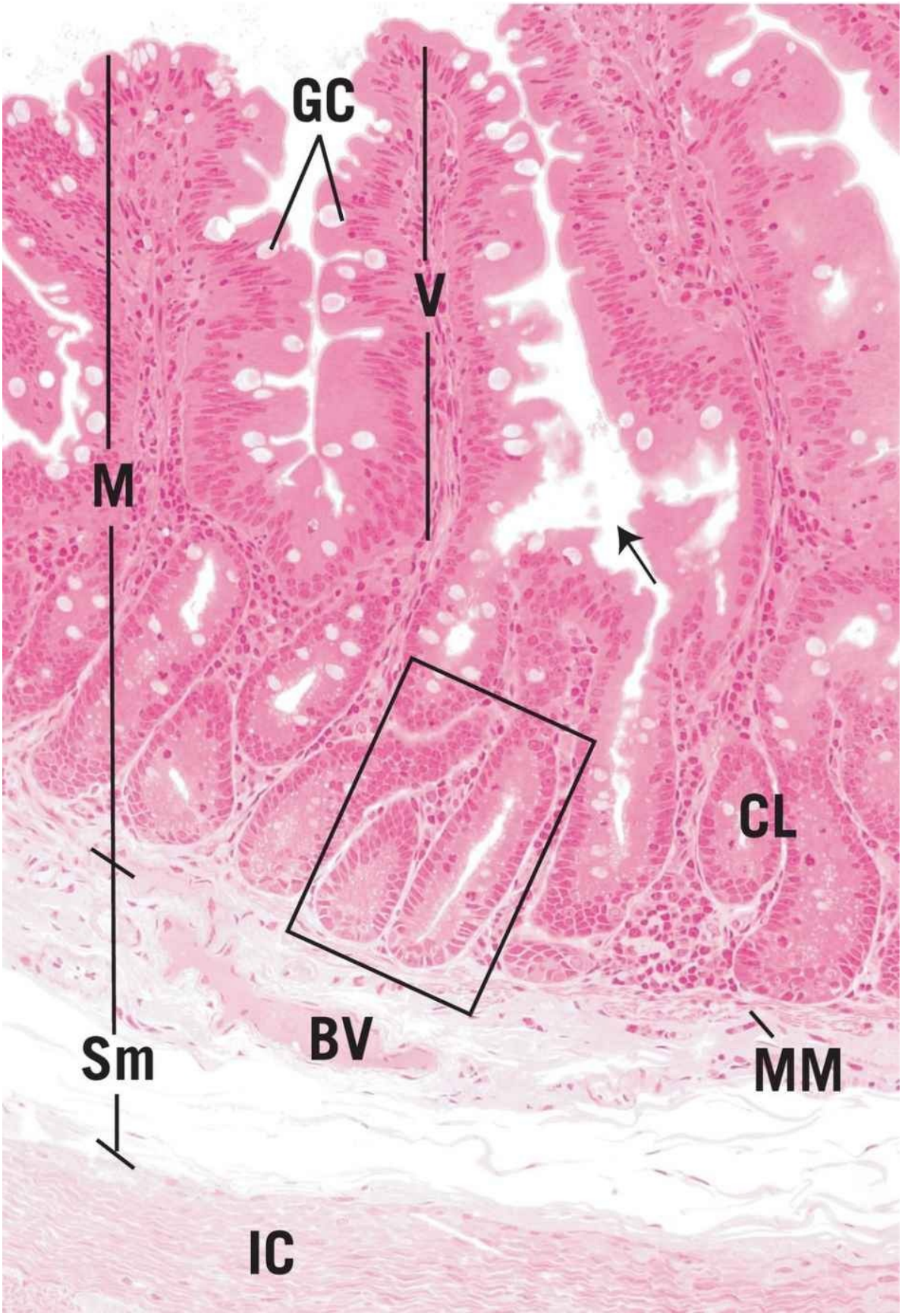
GC
V
M
CL
Sm
BV
MM
IC

FIGURE 1

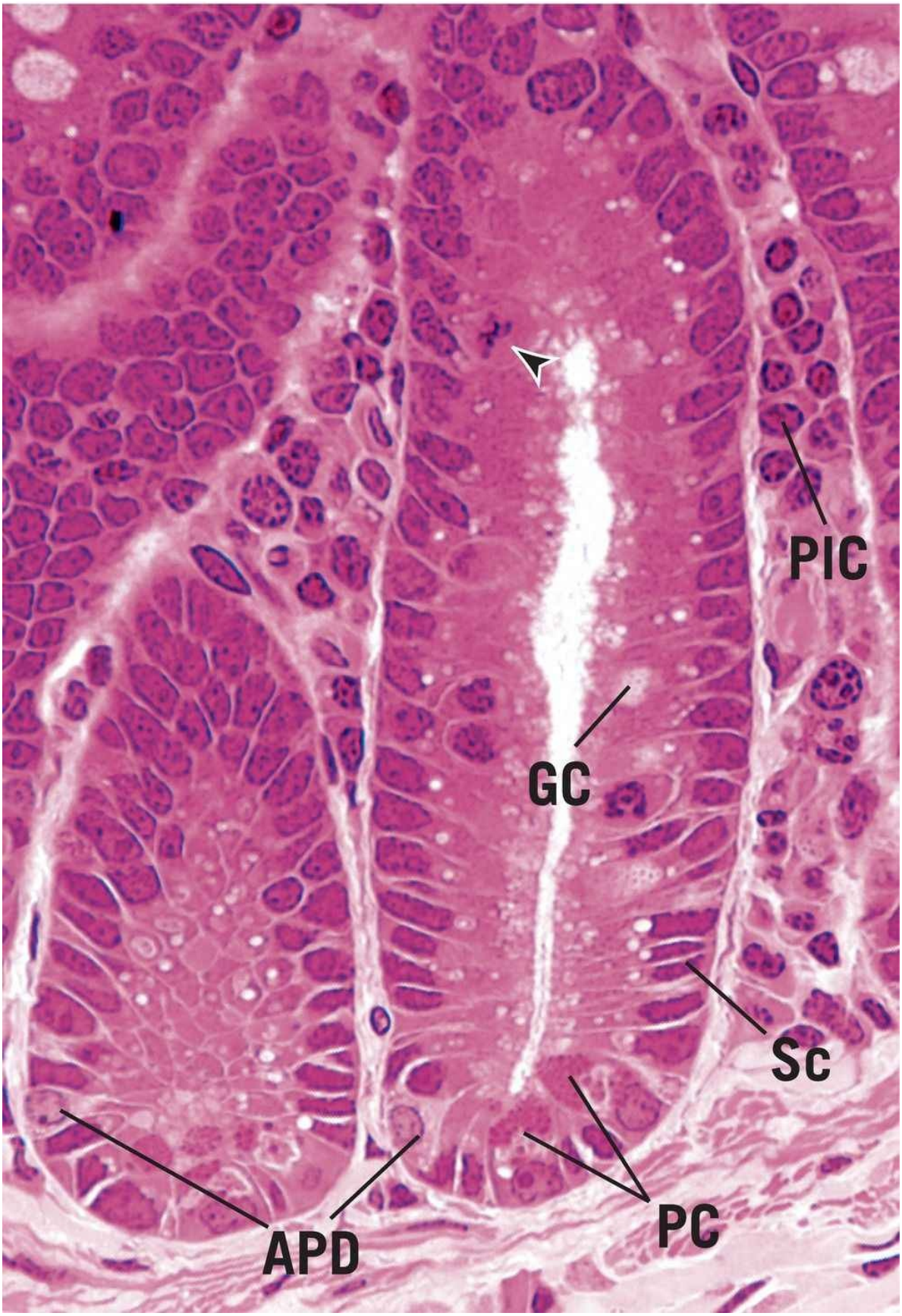
PIC
GC
Sc
APD
PC

FIGURE 2

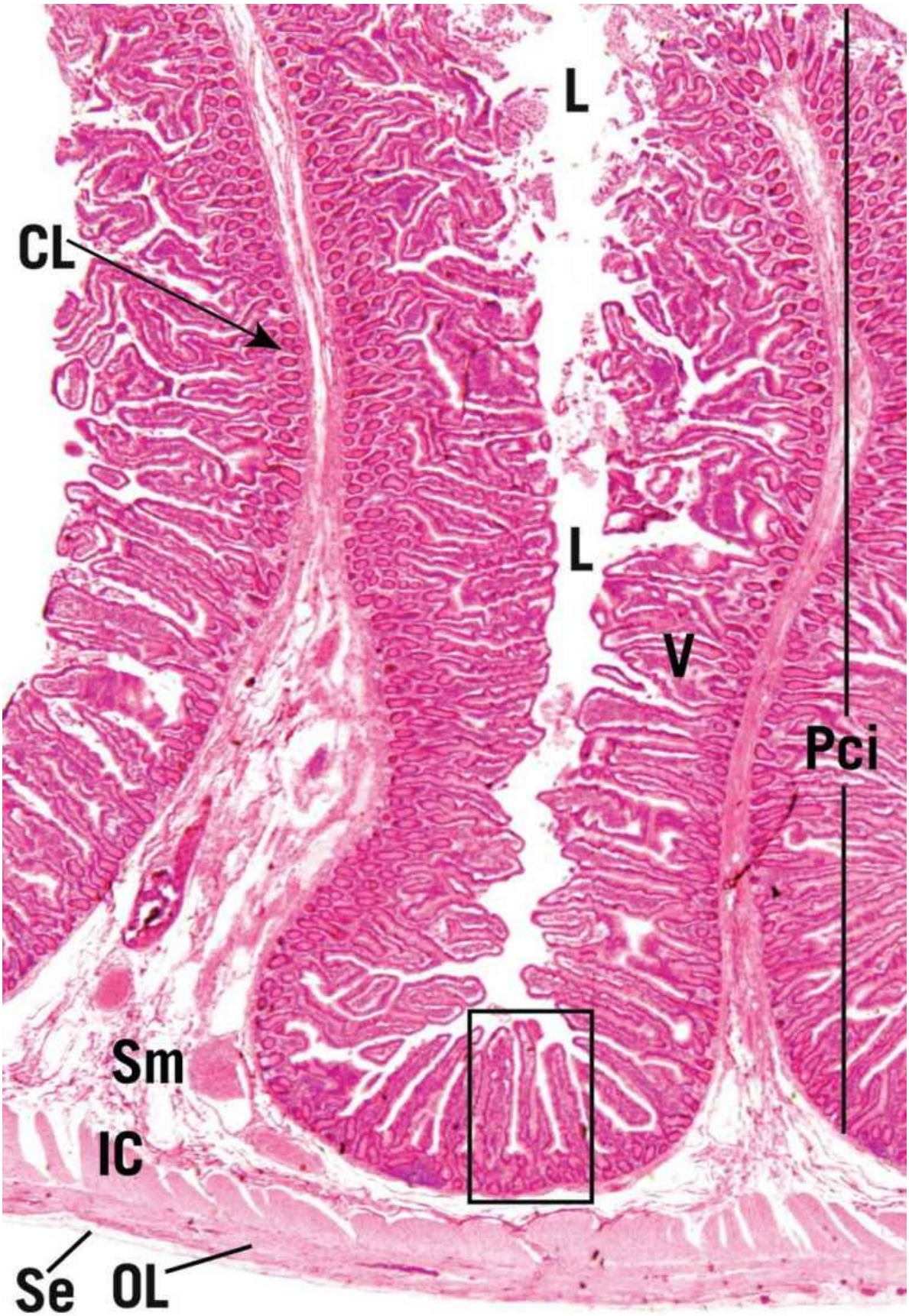
L
CL
L
V
Pci
Sm
IC
Se
OL

FIGURE 3

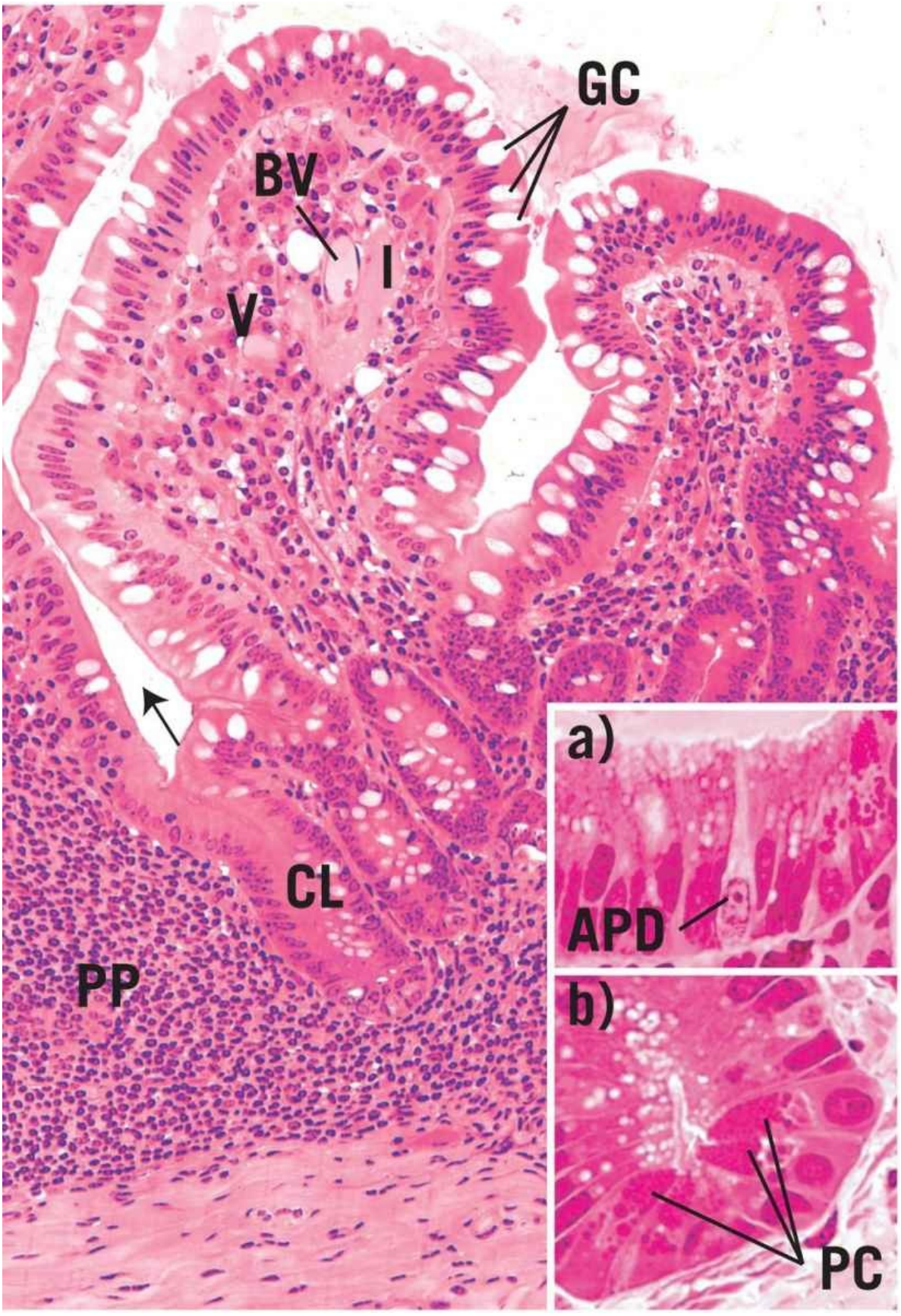
GC
BV
I
V
CL
PP
a)
APD
b)
PC

FIGURE 4

PLATE 14-6 Colon, Appendix

FIGURE 1 Colon. l.s. Monkey. Plastic section. ×132.

This photomicrograph depicts the mucosa and part of the submucosa of the colon. Note the absence of surface modifications such as pits and villi, which indicate that this section is not of the stomach or small intestines. The **epithelium** (Ep) lining the **lumen** (L) is simple columnar with numerous **goblet cells** (GC). The straight tubular glands are **crypts of Lieberkühn** (CL), which extend down to the **muscularis mucosae** (MM). The **inner circular** (IC) and **outer longitudinal** (OL) layers of smooth muscle comprising this region of the mucosa are evident. The **submucosa** (Sm) is very **vascular** (BV) and houses numerous **fat cells** (FC). The *boxed area* is presented at a higher magnification in Figure 2.

FIGURE 2 Colon. l.s. Monkey. Plastic section. ×540.

This photomicrograph is a higher magnification of the *boxed area* of Figure 1. The cell population of the **crypts of Lieberkühn** (CL) is composed of numerous **goblet cells** (GC), which deliver their mucus into the **lumen** (L) of the crypt. **Surface epithelial cells** (SEC) as well as undifferentiated stem cells are also present. The latter undergo mitosis to repopulate the epithelial lining. **DNES cells** (APD) constitute a small percentage of the cell population. Note that Paneth cells are not present in the colon. The **lamina propria** (LP) is very cellular, housing many **lymphoid cells** (LC). The **inner circular** (IC) and **outer longitudinal** (OL) smooth muscle layers of the **muscularis mucosae** (MM) are evident.

FIGURE 3 Appendix. x.s. Paraffin section. ×132.

The cross-section of the appendix displays a **lumen** (L) that frequently contains

debris (*arrow*). The lumen is lined by a simple columnar **epithelium** (Ep), consisting of many **goblet cells** (GC). **Crypts of Lieberkühn** (CL) are relatively shallow in comparison with those of the colon. The **lamina propria** (LP) is highly infiltrated with **lymphoid cells** (LC), derived from **lymphatic nodules** (LN) of the **submucosa** (Sm) and lamina propria. The **muscularis mucosae** (MM) delineates the border between the lamina propria and the submucosa.

FIGURE 4 Anorectal junction. l.s. Human. Paraffin section. ×132.

The anorectal junction presents a superficial similarity to the esophagogastric junction because of the abrupt epithelial transition. The **simple columnar epithelium** (CE) of the rectum is replaced by the **stratified squamous epithelium** of the **anal canal** (AC). The **crypts of Lieberkühn** (CL) of the anal canal are shorter than those of the colon. The **lamina propria** (LP) is infiltrated by **lymphoid cells** (LC).

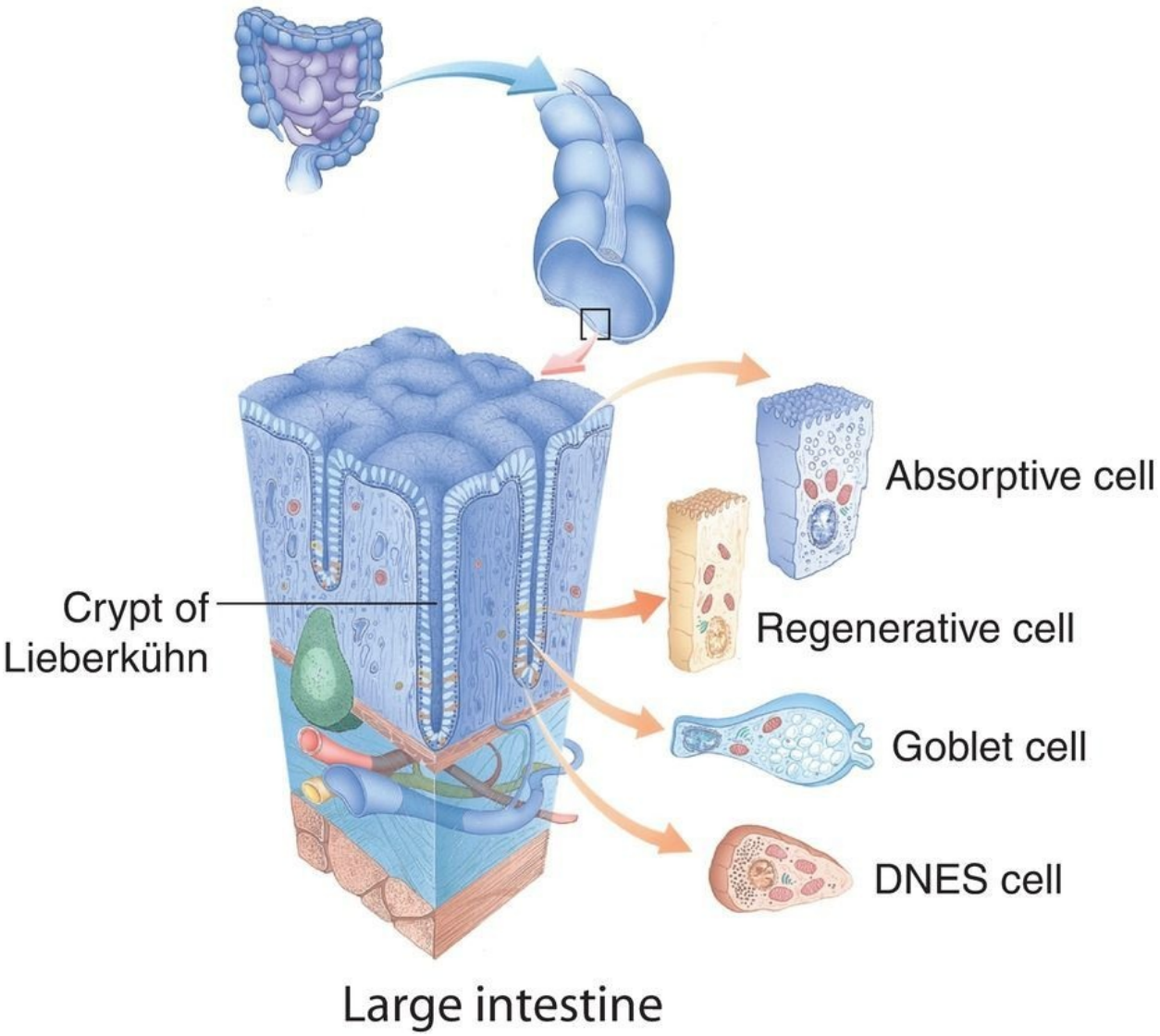

KEY

AC	anal canal	**FC**	fat cell	**MM**	muscularis mucosae
APD	DNES cell	**GC**	goblet cell	**OL**	outer longitudinal muscle
BV	blood vessels	**IC**	inner circular muscle		
CE	simple columnar epithelium	**L**	lumen	**SE**	stratified squamous epithelium
CL	crypts of Lieberkühn	**LC**	lymphoid cell	**SEC**	surface epithelial cell
EP	epithelium	**LN**	lymphatic nodule	**Sm**	submucosa
		LP	lamina propria		

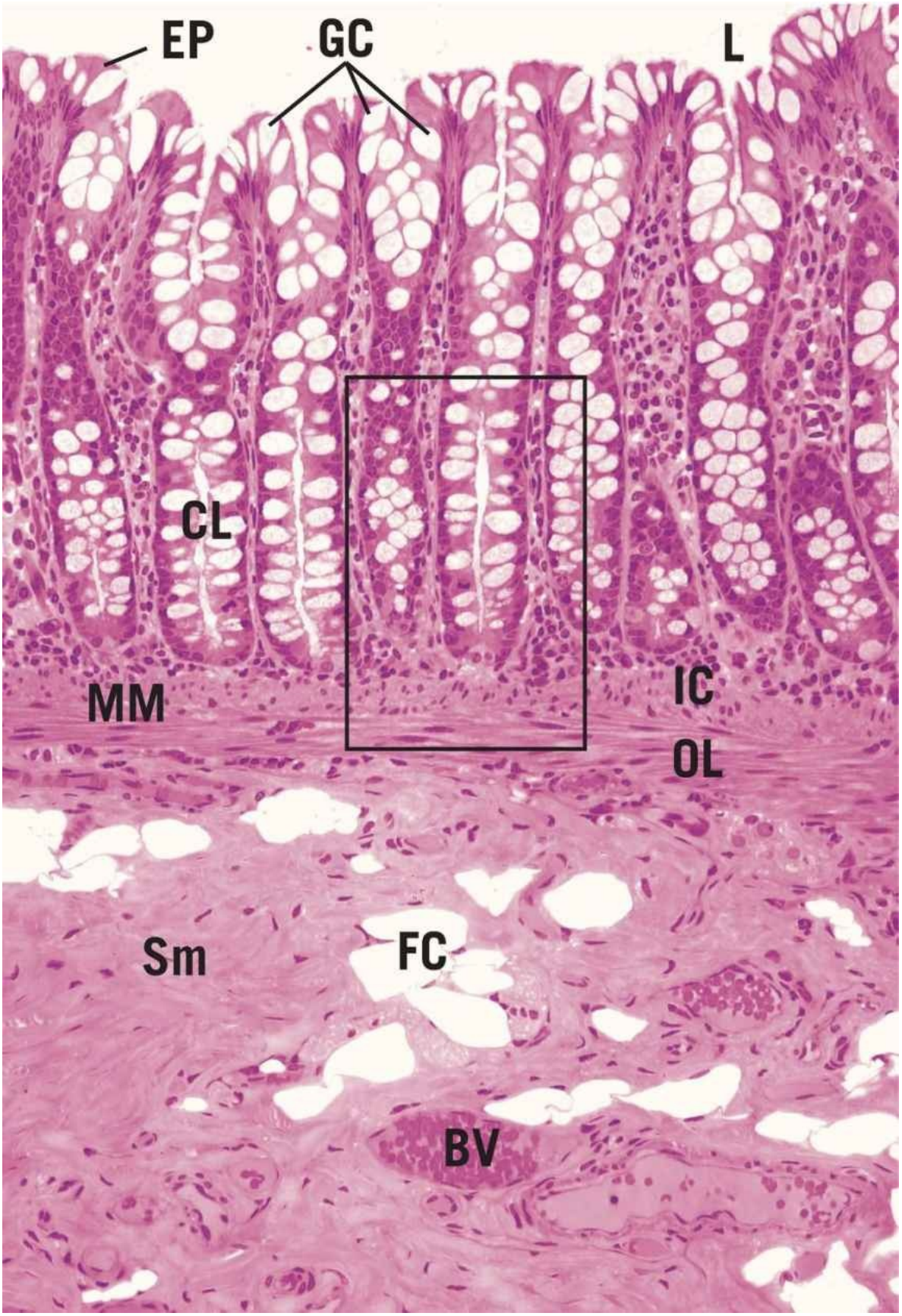
EP
GC
L
CL
MM
IC
OL
Sm
FC
BV

FIGURE 1

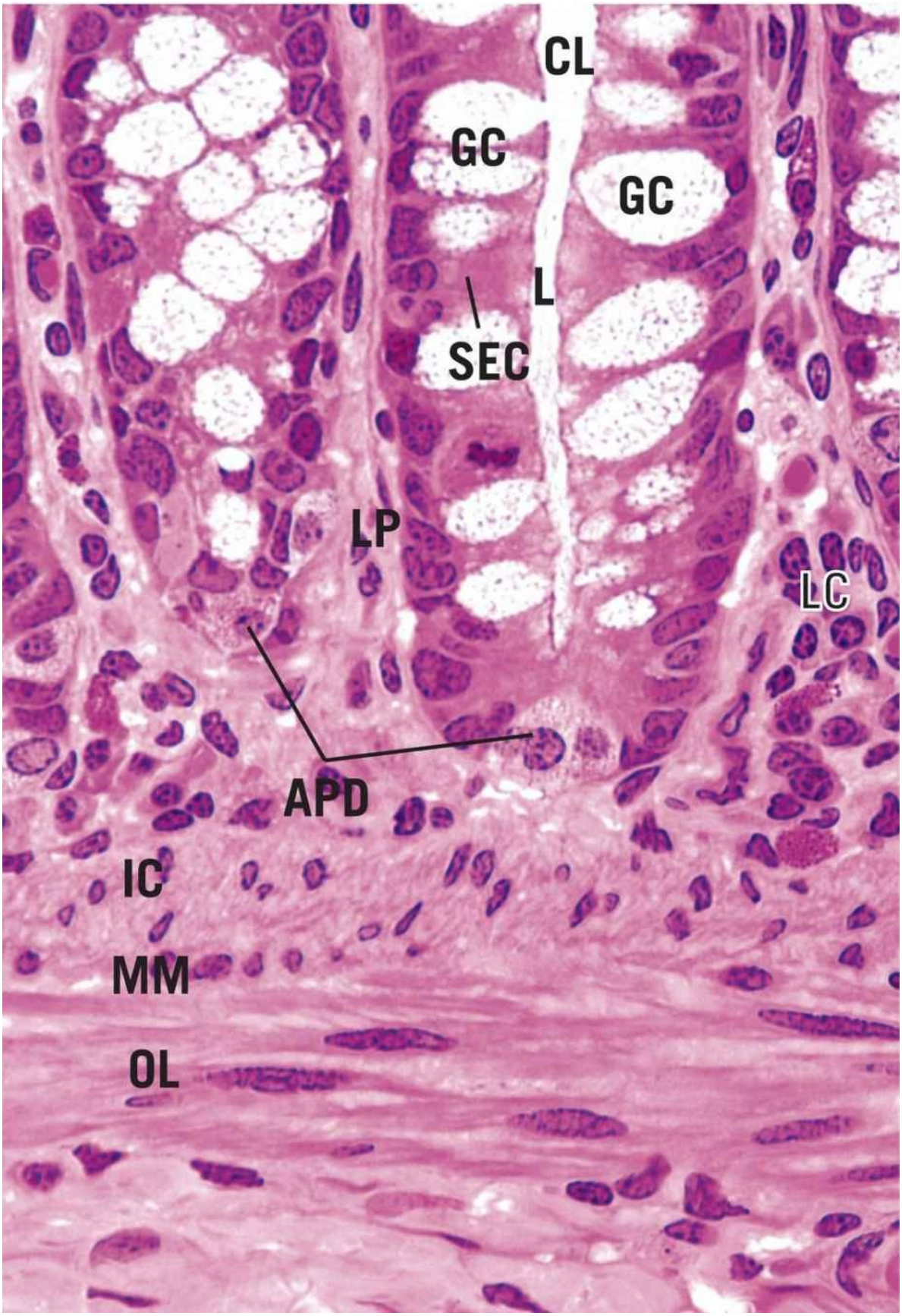
CL
GC
GC
L
SEC
LP
LC
APD
IC
MM
OL

FIGURE 2

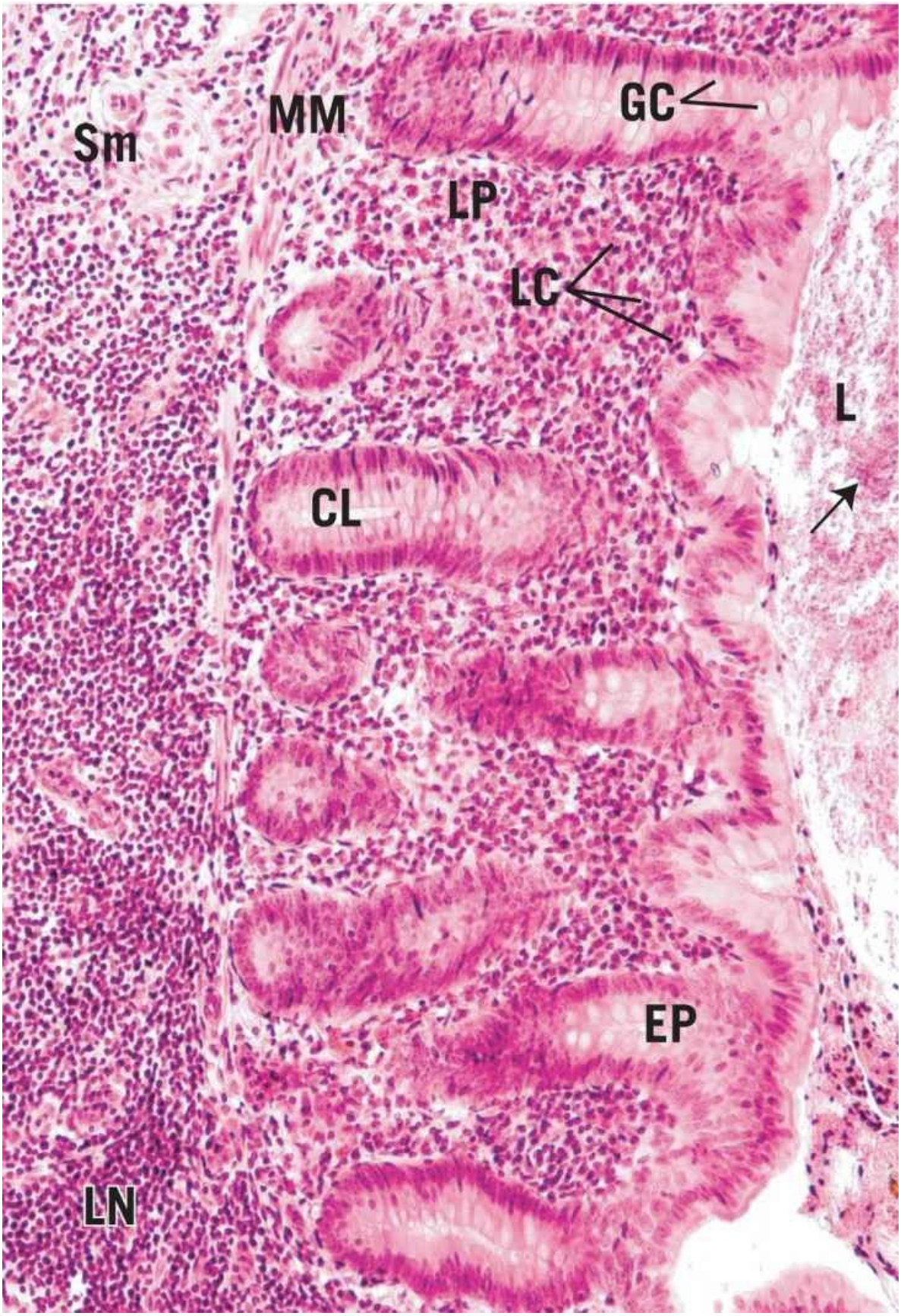
Sm
MM
GC
LP
LC
L
CL
EP
LN

FIGURE 3

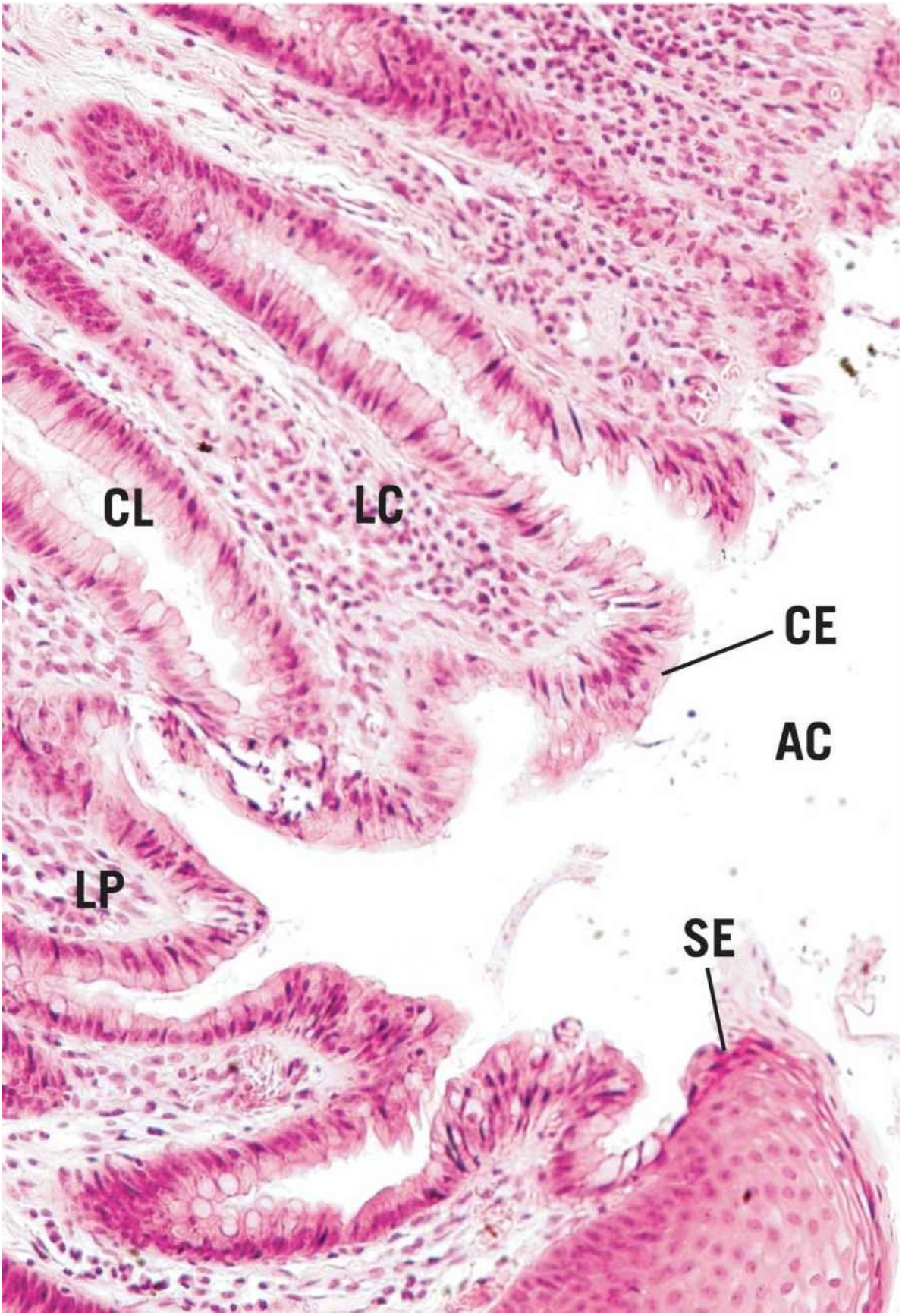
CL
LC
CE
AC
LP
SE

FIGURE 4

PLATE 14-7 Colon, Electron Microscopy

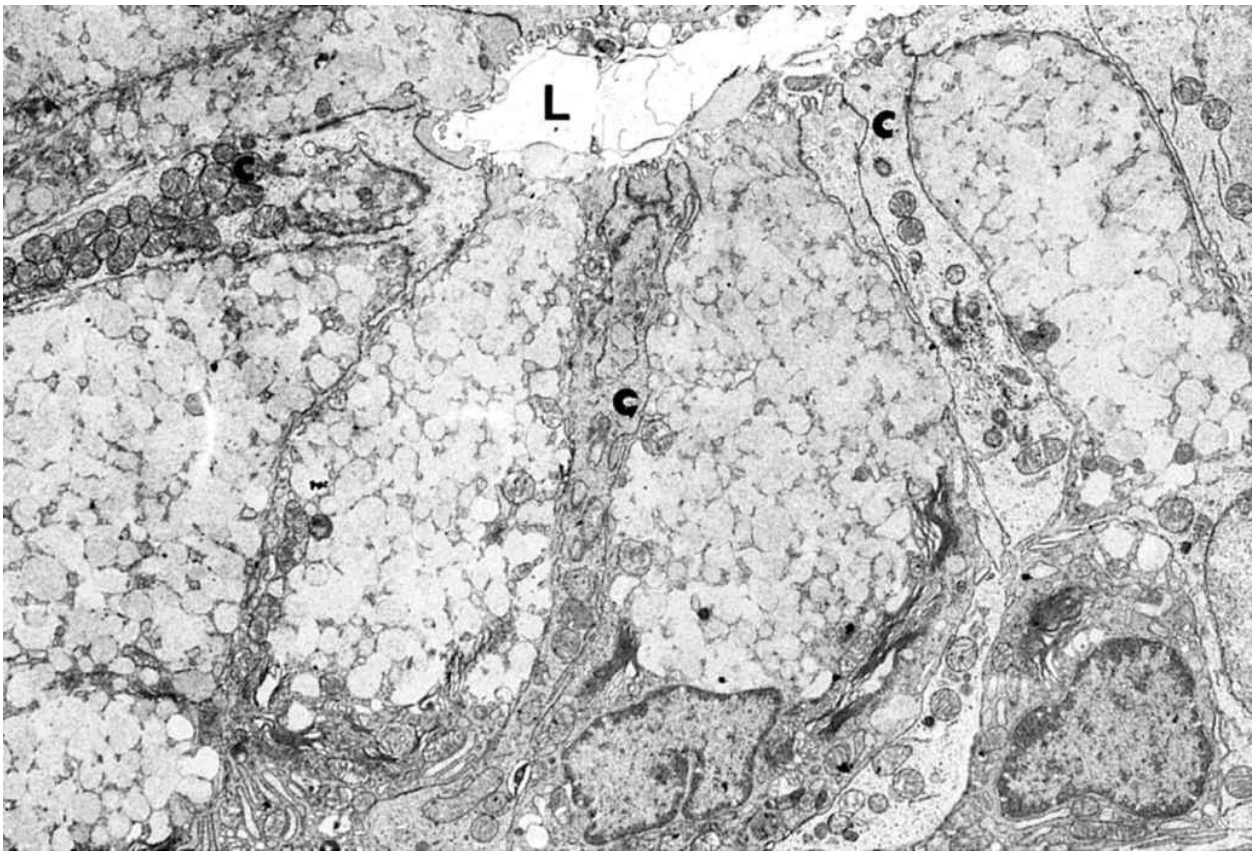

FIGURE 1

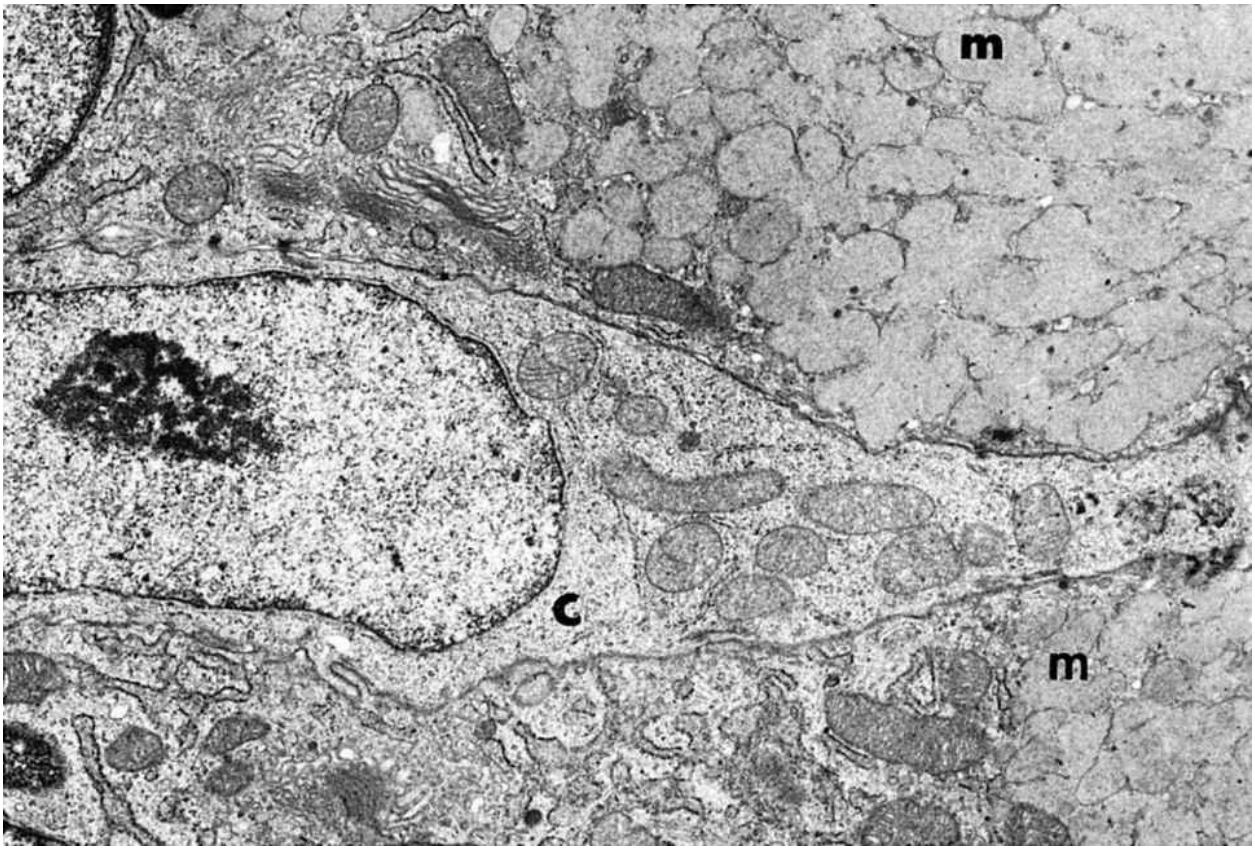

FIGURE 2

FIGURE 1 Colon. Rat. Electron microscopy. ×3,780.

The deep aspect of the crypt of Lieberkühn presents **columnar cells** (c) and deep crypt cells that produce a mucous type of secretion that is delivered into the **lumen** (L) of the crypt. (From Altmann GG. Morphological observations on mucus-secreting nongoblet cells in the deep crypts of the rat ascending colon. Am J Anat 1983;167:95–117.)

FIGURE 2 Colon. Rat. Electron microscopy. ×12,600.

At a higher magnification of the deep aspect of the crypt of Lieberkühn, the deep crypt cells present somewhat electron-dense **vacuoles** (m). Note that many of these vacuoles coalesce, forming amorphous vacuolar profiles. The slender **columnar cell** (C) displays no vacuoles but does possess numerous mitochondria and occasional profiles of rough endoplasmic reticulum. Observe

the large, oval nucleus and clearly evident nucleolus. (From Altmann GG. Morphological observations on mucus-secreting nongoblet cells in the deep crypts of the rat ascending colon. Am J Anat 1983;167:95–117.)

PLATE 14-8 Colon, Scanning Electron Microscopy

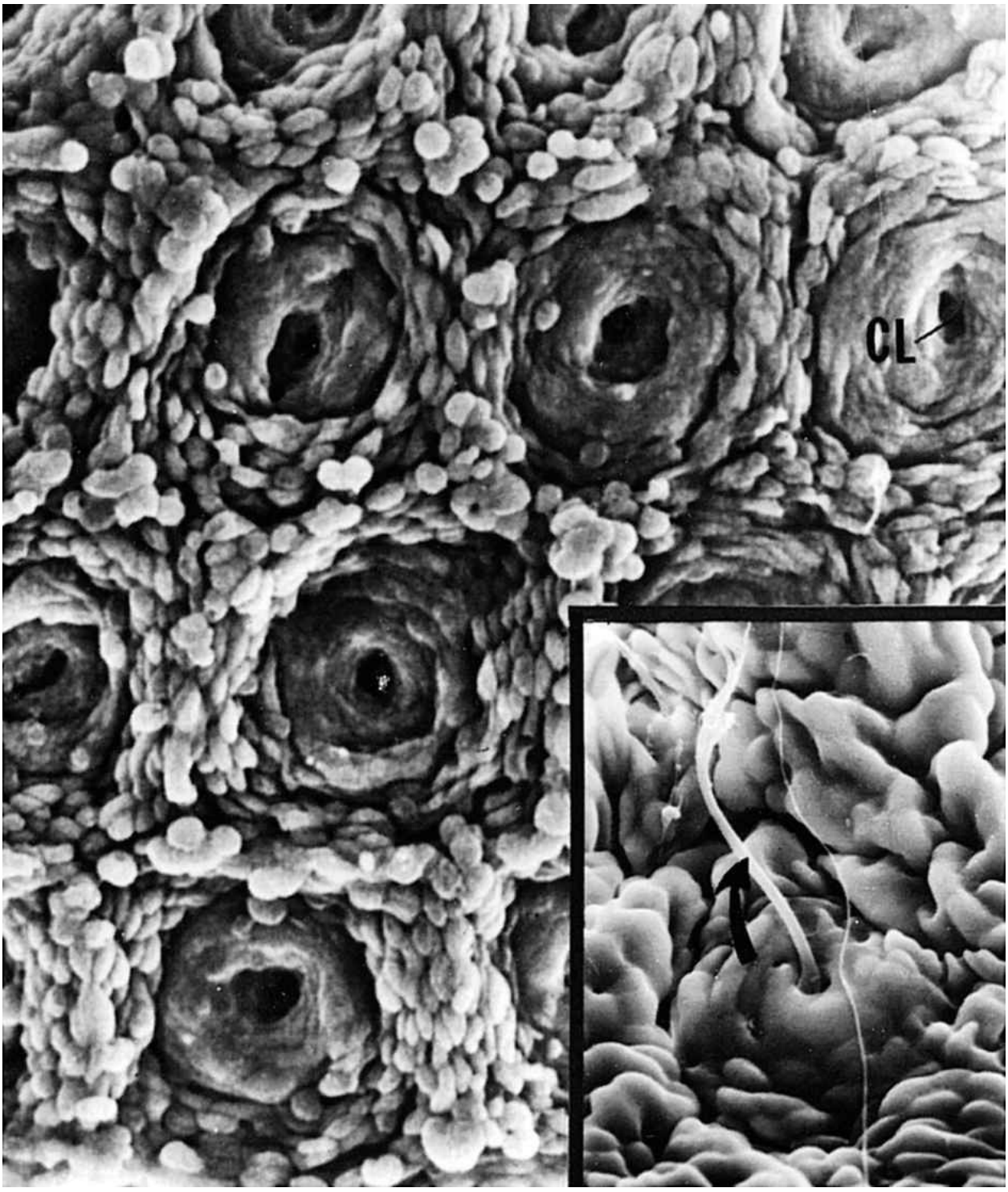

FIGURE 1

FIGURE 1 Colon. Monkey. Scanning electron microscopy. ×614.

This scanning electron micrograph displays the openings of the **crypts of Lieberkühn** (CL) as well as the cells lining the mucosal surface. (From Specian RD, Neutra MR. The surface topography of the colonic crypt in rabbit and monkey. Am J Anat 1981;160:461–472.) *Inset*. **Colon. Rabbit. Scanning electron microscopy**. × 778. The openings of the crypts of Lieberkühn are not as regularly arranged in the rabbit as in the monkey. Observe the mucus arising from the crypt opening (*arrow*). (From Specian RD, Neutra MR. The surface topography of the colonic crypt in rabbit and monkey. Am J Anat 1981;160:461–472.)

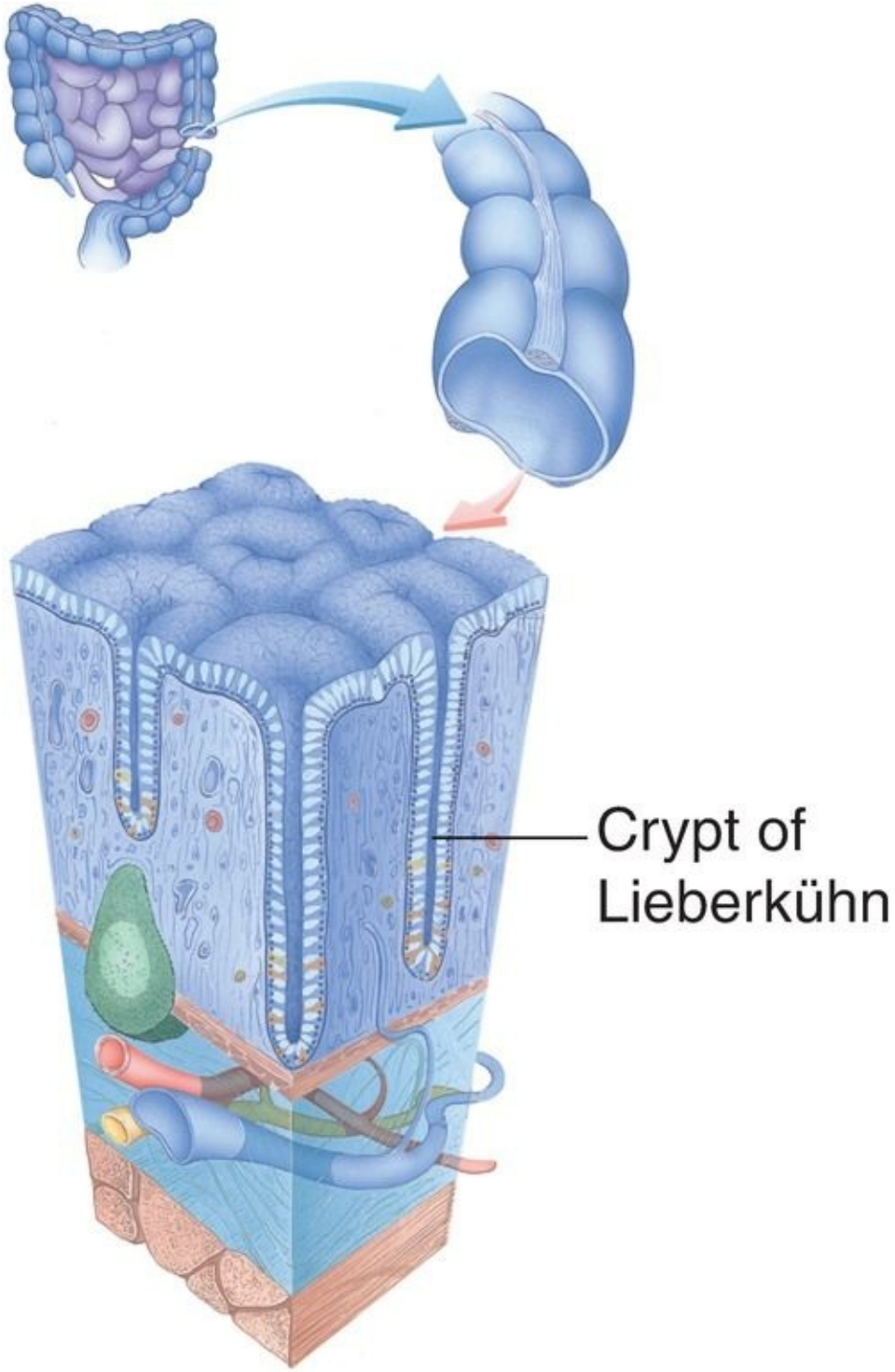

Large intestine

Selected Review of Histologic Images

REVIEW PLATE 14-1

FIGURE 1 Cardiac stomach x.s. Dog. Paraffin section. ×132.

Note the **simple columnar epithelium** (E) lining both the stomach and the **gastric pits** (GP) and that these gastric pits open into the **lumen** (L) of the cardiac stomach. The **lamina propria** (LP) houses **cardiac glands** (CG) and is richly **vascularized** (BV). The inner circular muscle fibers of the **muscularis mucosae** (MM) are shown to advantage.

FIGURE 2 Cardiac stomach x.s. Dog. Paraffin section. ×270.

This is a higher magnification of the left hand side of the previous figure. Note that the **lumen** (L) is lined by a **simple columnar epithelium** (E) and that this epithelial lining continues into the **gastric pits** (GP). The **vascular** (BV) **lamina propria** (LP) houses **cardiac glands** (CG), which deliver their secretion into the bottom of the gastric pits.

FIGURE 3 Cardiac stomach x.s. Dog. Paraffin section. ×540.

This is a higher magnification of the right hand side of Figure 2. Note that the base of the **gastric pit** (GP) receives a **cardiac gland** (CG). The **lamina propria** (LP) of the mucosa is rich in **blood vessels** (BV). The *arrows* depict **parietal cells** of the cardiac glands.

FIGURE 4 Fundic stomach x.s. Dog. Paraffin section. ×270.

The **simple columnar epithelium** (E) that lines the **lumen** (L) of the fundic stomach continues into the **gastric pits** (GP). The **vascular** (BV) lamina propria is crowded with **fundic glands** (FG).

KEY

BV	blood vessel (vascular)	**FG**	fundic gland	**LP**	lamina propria
CG	cardiac gland	**GP**	gastric pit	**MM**	muscularis mucosae
E	simple columnar epithelium	**L**	lumen		

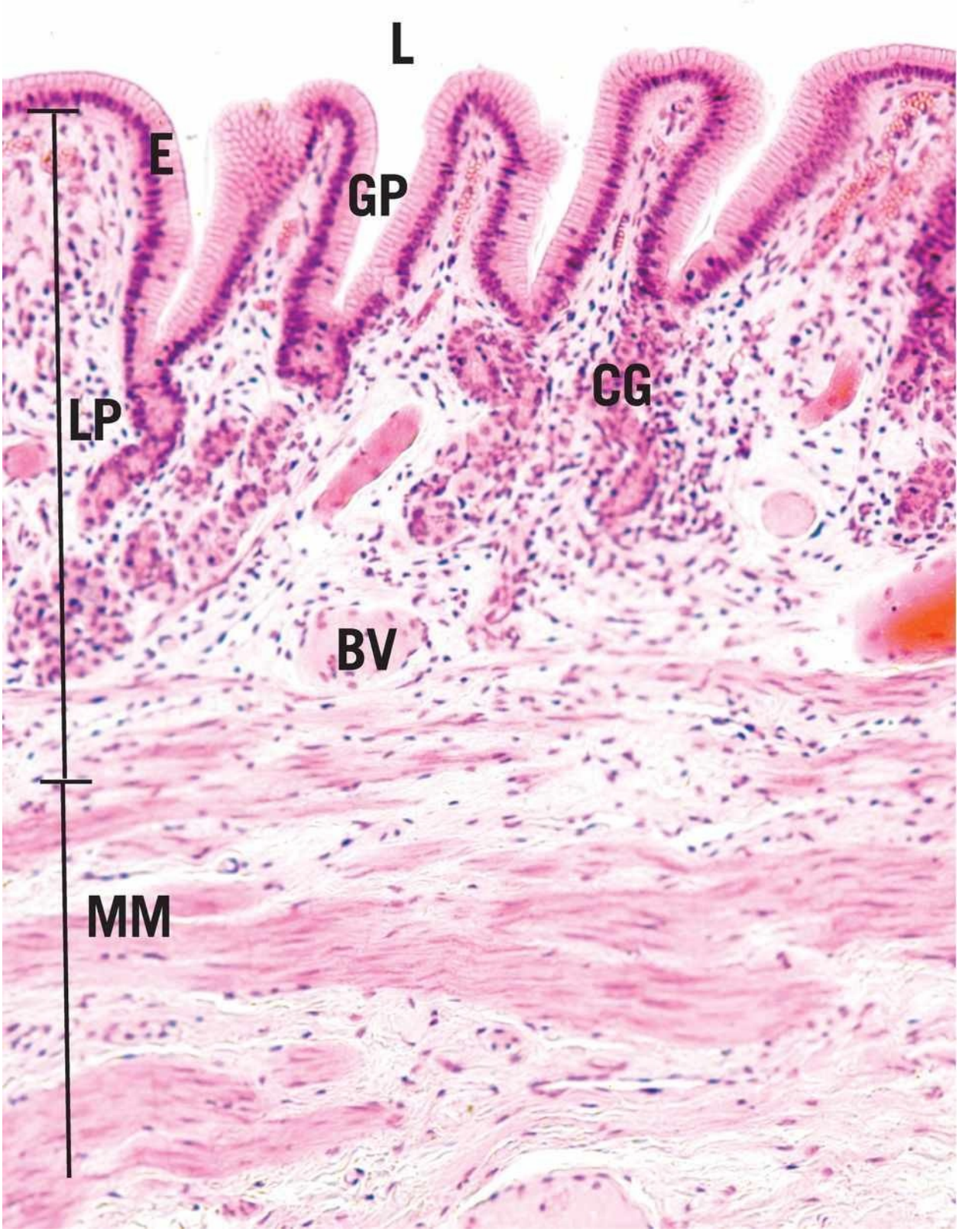

FIGURE 1

FIGURE 2

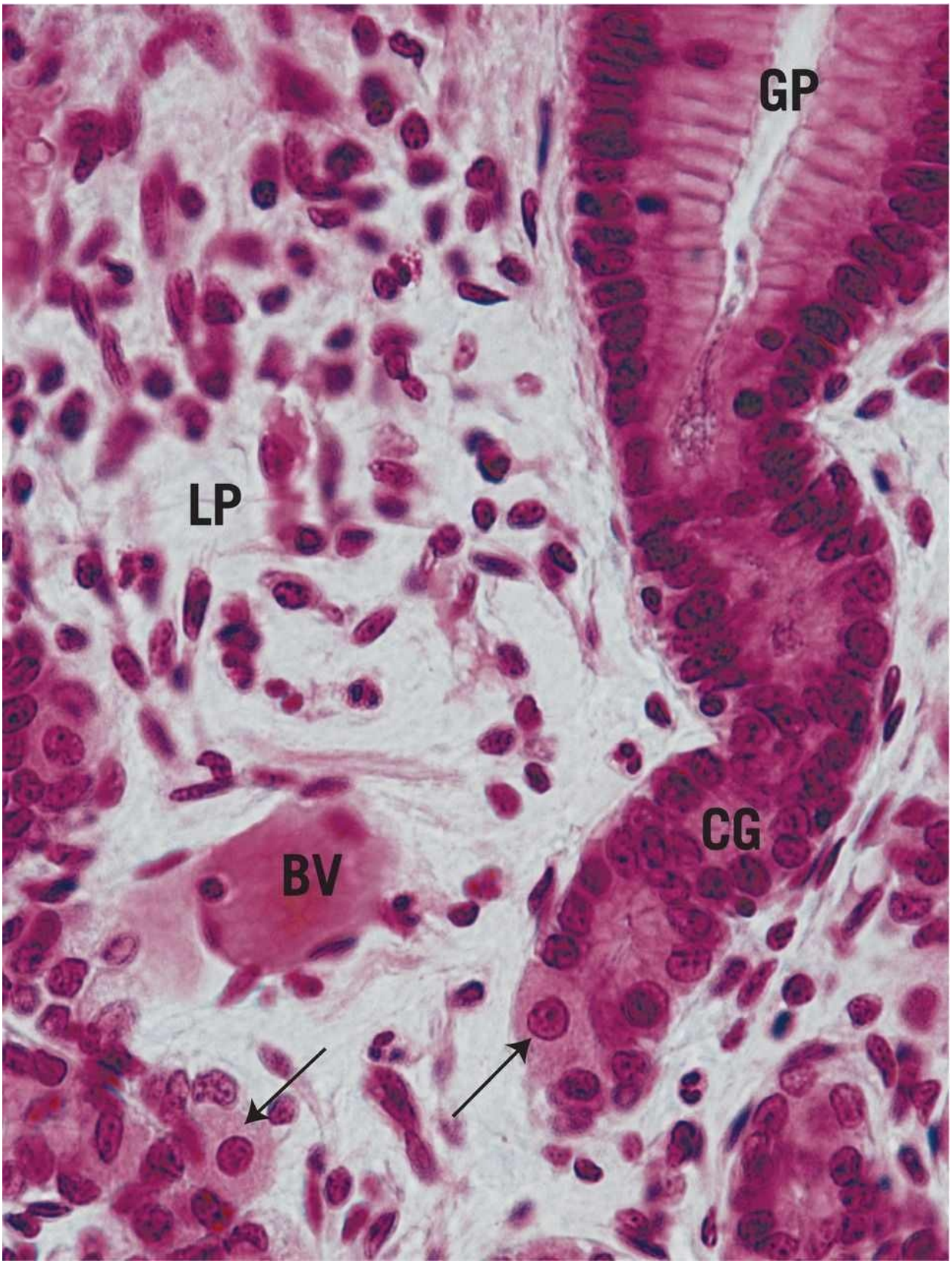

FIGURE 3

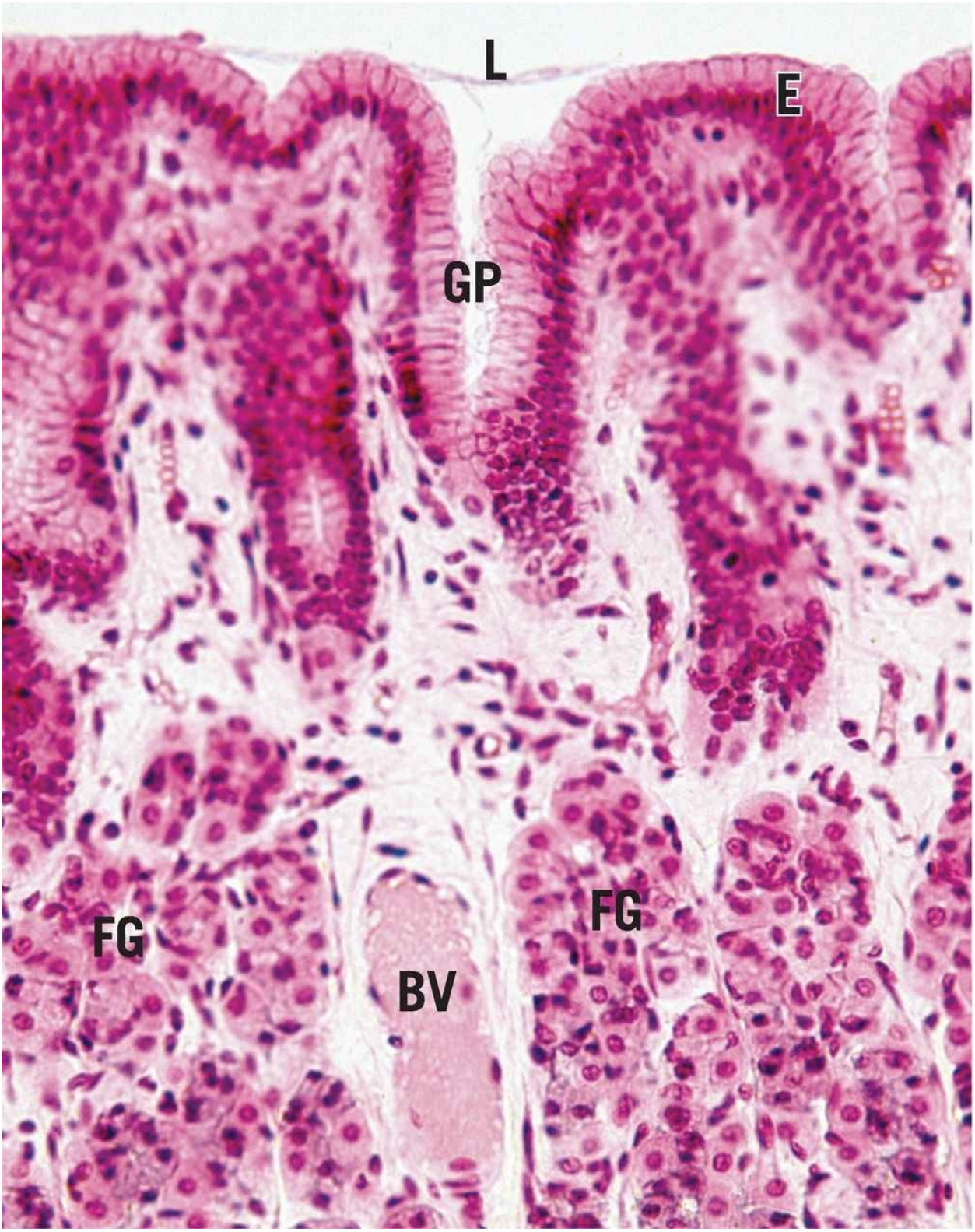

FIGURE 4

REVIEW PLATE 14-2

FIGURE 1 Duodenum x.s. Paraffin section. ×56.

This low-power photomicrograph of the duodenum displays its entire extent from the **lumen** (L) to the outer longitudinal layer of its **muscularis externa** (ME). Note the presence of the finger-like **villi** (V) and that the **crypts of Lieberkühn** (CL) extend to the **muscularis mucosae** (*arrow*). The **glands of Brunner** (GB) occupy most of the submucosa.

FIGURE 2 Duodenum x.s. Paraffin section. ×132.

This photomicrograph of the duodenum displays the submucosa, housing the **glands of Brunner** (GB), **muscularis externa** (ME), and the **serosa** (*arrow*). The bases of the **crypts of Lieberkühn** (CL) are evident as they nestle against the **muscularis mucosae** (MM) and the **connective tissue** (CT) of the submucosa contacts the **inner circular layer** (IC) of the muscularis externa. The **outer longitudinal layer** (OL) abuts the subserosal connective tissue.

FIGURE 3 Duodenum. Auerbach's myenteric plexus l.s. Paraffin section. ×540

This photomicrograph of a longitudinal section of the duodenum and that is the reason that the smooth muscle cells of the **inner circular layer** (IC) of the muscularis externa are cut in cross-section and the smooth muscle cells of the **outer longitudinal layer** (OL) are cut along their longitudinal axis. The subserosal connective tissue and the **serosa** (*arrow*) are clearly evident. Note that **Auerbach's myenteric plexus** (AMP) is lodged between the inner circular and outer longitudinal muscle layers of the muscularis externa. Observe the **blood vessels** (BV) that serve the muscularis externa as well as the autonomic nerve plexus.

FIGURE 4 Colon x.s. Paraffin section. ×132.

This photomicrograph of the large intestine displays that there are no villi in the colon. Observe that the **crypts of Lieberkühn** (CL) are richly endowed by **goblet cells** (GC). Note the presence of the **muscularis mucosae** (MM).

KEY

BV	blood vessel	**GC**	goblet cell	**MM**	muscularis mucosae
CL	crypts of Lieberkühn	**IC**	inner circular layer	**OL**	outer longitudinal layer
CT	connective tissue	**L**	lumen	**V**	villi
GB	glands of Brunner	**ME**	muscularis externa		

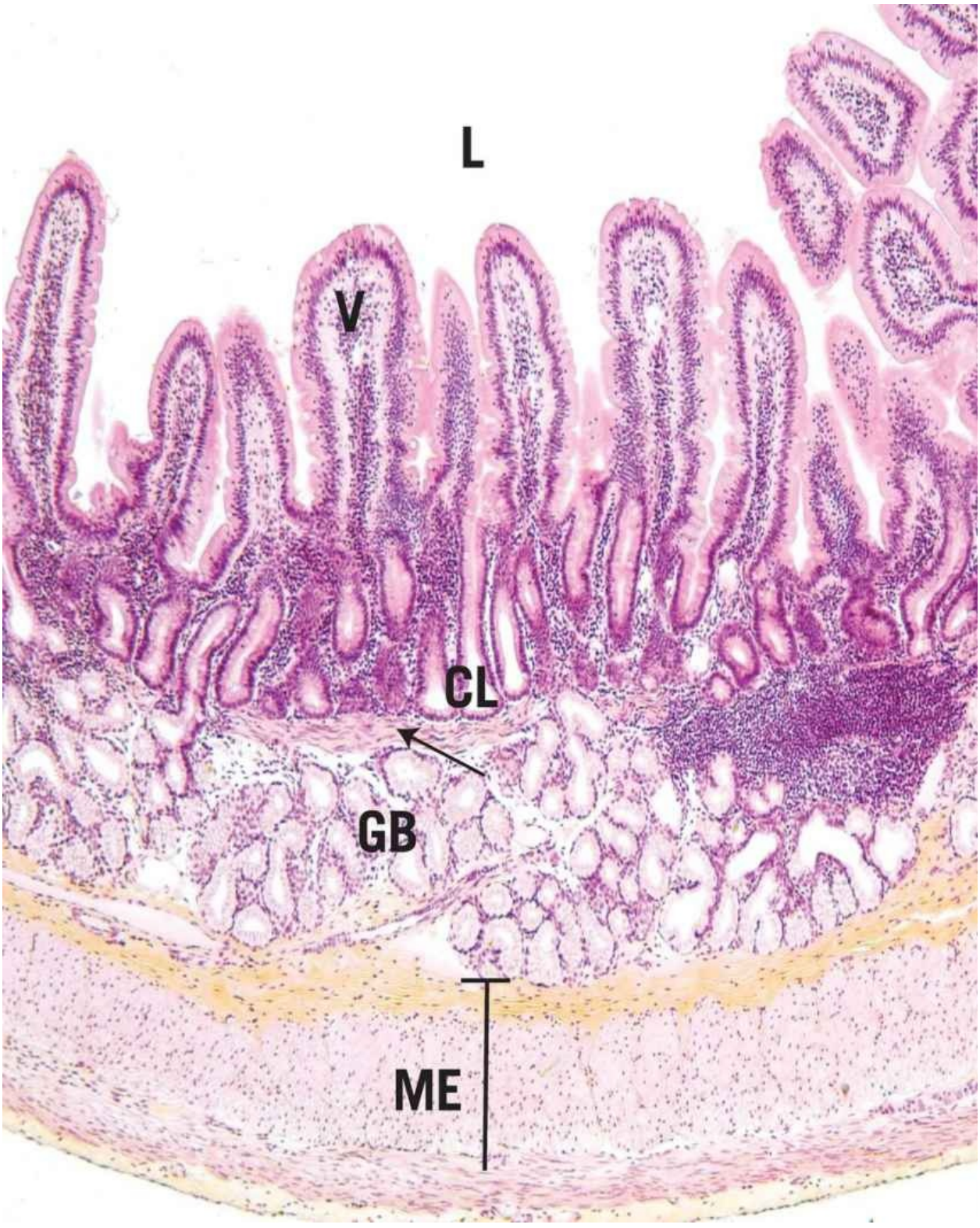

FIGURE 1

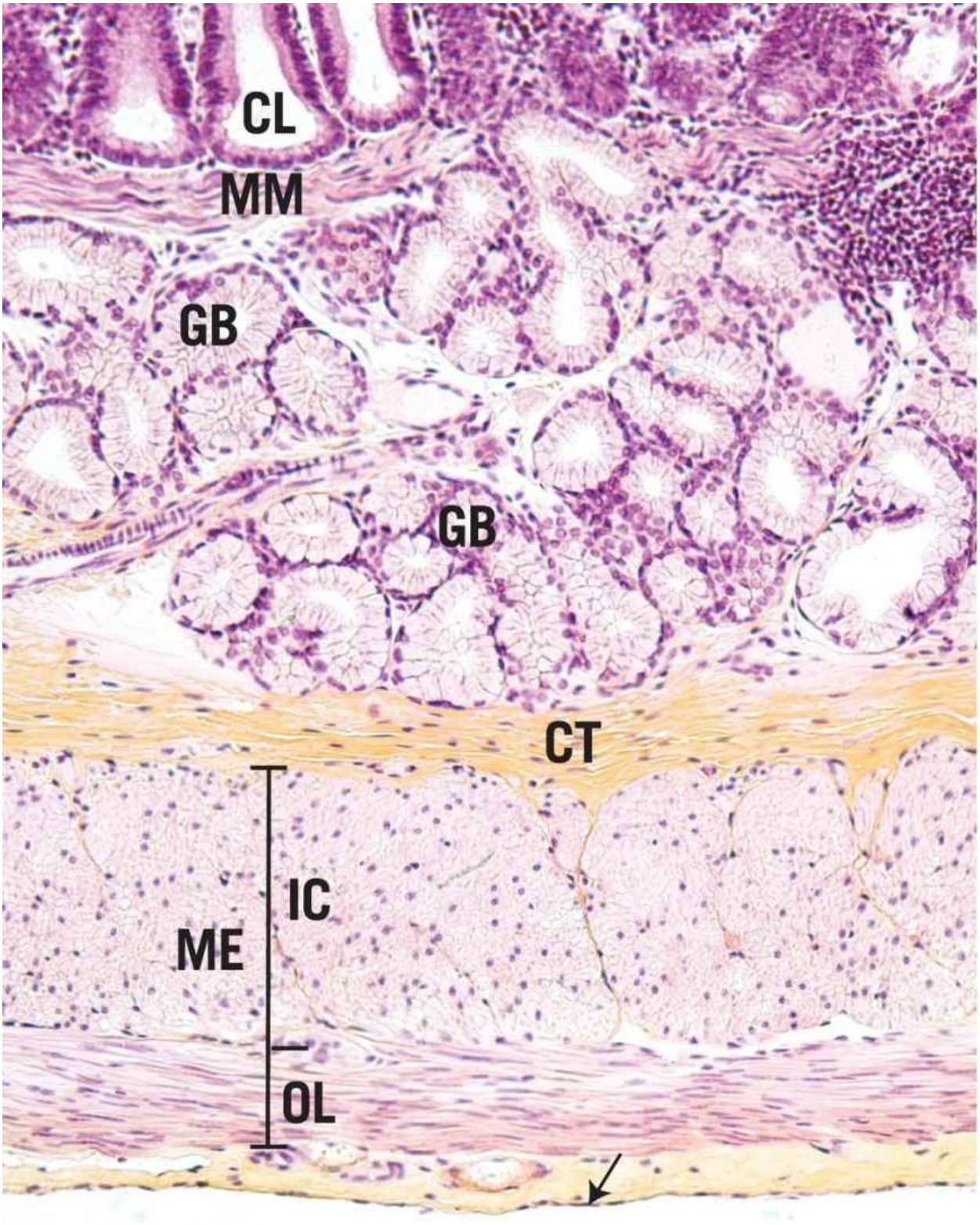

FIGURE 2

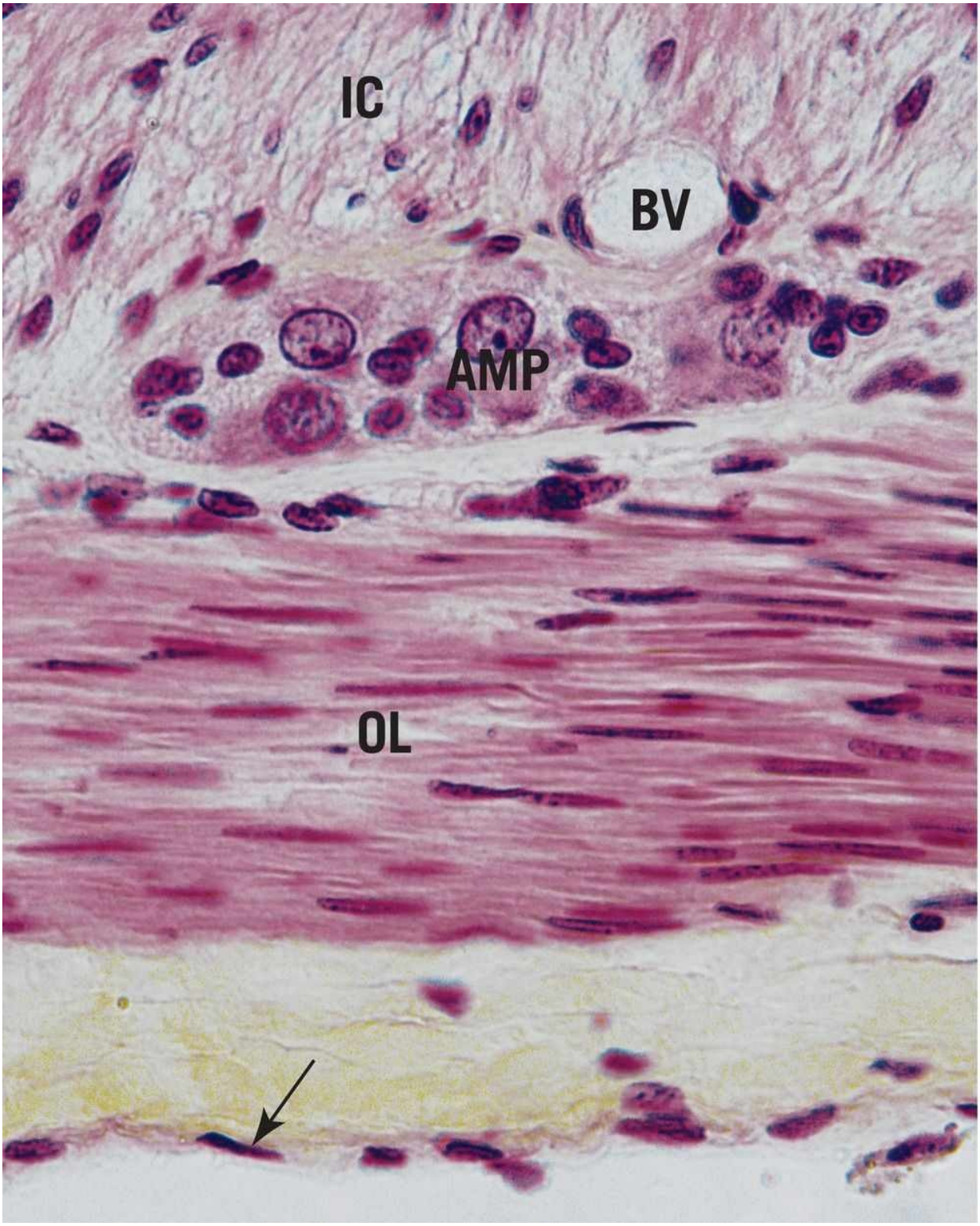

FIGURE 3

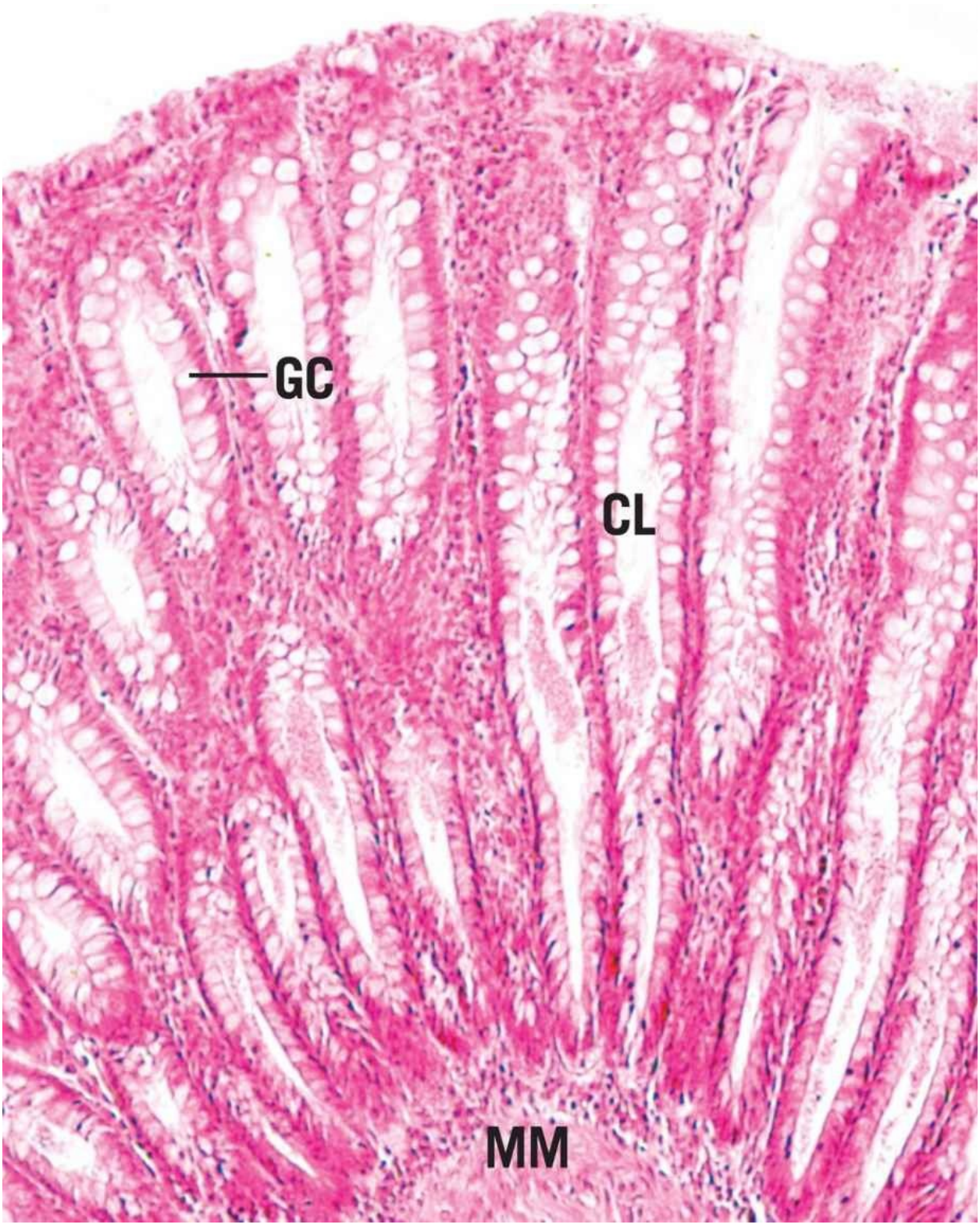

FIGURE 4

Summary of Histological Organization

I. ESOPHAGUS

The **esophagus** is a long, muscular tube that delivers the **bolus** of food from the **pharynx** to the **stomach**. The esophagus, as well as the remainder of the digestive tract, is composed of four concentric layers: **mucosa**, **submucosa**, **muscularis externa**, and **adventitia**. The **lumen** of the esophagus is normally collapsed.

A. Mucosa

The **mucosa** has three regions: **epithelium**, **lamina propria**, and **muscularis mucosae**. It is thrown into longitudinal folds.

1. Epithelium

The **epithelium** is **stratified squamous nonkeratinized**.

2. Lamina Propria

The **lamina propria** is a loose connective tissue that contains mucus-producing **esophageal cardiac glands** in some regions of the esophagus.

3. Muscularis Mucosae

The **muscularis mucosae** is composed of a single layer of **longitudinally** oriented **smooth muscle**.

B. Submucosa

The **submucosa**, composed of fibroelastic connective tissue, is thrown into longitudinal folds. The **esophageal glands proper** of this layer produce a mucous secretion. **Meissner's submucosal plexus** houses postganglionic parasympathetic nerve cells.

C. Muscularis Externa

The **muscularis externa** is composed of **inner circular** (tight helix) and **outer longitudinal** (loose helix) **muscle layers**. In the upper one-third of the esophagus, these consist of **skeletal muscle**, in the middle one-third, they consist of **skeletal** and **smooth muscle**, and in the lower one-third, they consist of **smooth muscle**. **Auerbach's myenteric plexus** is located between the two layers of muscle.

D. Adventitia

The **adventitia** of the esophagus is composed of fibrous connective tissue. Inferior to the diaphragm, the esophagus is covered by a **serosa**.

II. STOMACH

The **stomach** is a sac-like structure that receives food from the **esophagus** and delivers its contents, known as chyme, into the **duodenum**. The stomach has three histologically recognizable regions: **cardiac**, **fundic**, and **pyloric**. The **mucosa** and **submucosa** of the empty stomach are thrown into folds, known as **rugae**, that disappear in the distended stomach.

A. Mucosa

The **mucosa** presents **gastric pits**, the bases of which accept the openings of **gastric glands**.

1. Epithelium

The **simple columnar epithelium** has no goblet cells. The cells composing this epithelium are known as **surface lining cells** and extend into the gastric pits.

2. Lamina Propria

The **lamina propria** houses numerous **gastric glands**, slender blood vessels, and various connective tissue and **lymphoid cells**.

a. Cells of Gastric Glands

Gastric glands are composed of the following cell types: **parietal** (**oxyntic**) **cells**, **chief** (**zymogenic**) **cells**, **mucous neck cells**, **DNES** (**enteroendocrine**)

cells, and **regenerative cells**. Glands of the **cardiac region** have no **chief** and only a few **parietal cells**. Glands of the **pyloric region** are short and possess no chief cells and only a few parietal cells. Most of the cells are mucus-secreting cells resembling **mucous neck cells**. Glands of the **fundic region** possess all five cell types.

3. Muscularis Mucosae

The **muscularis mucosae** is composed of an **inner circular** and an **outer longitudinal smooth muscle** layer. A third layer may be present in certain regions.

B. Submucosa

The **submucosa** contains no glands. It houses a vascular plexus as well as **Meissner's submucosal plexus**.

C. Muscularis Externa

The **muscularis externa** is composed of three smooth muscle layers: the **inner oblique**, the **middle circular**, and the **outer longitudinal**. The middle circular forms the **pyloric sphincter**. **Auerbach's myenteric plexus** is located between the circular and longitudinal layers.

D. Serosa

The stomach is covered by a connective tissue coat enveloped in visceral peritoneum, the **serosa**.

III. SMALL INTESTINE

The **small intestine** is composed of three regions: **duodenum**, **jejunum**, and **ileum**. The **mucosa** of the small intestine presents folds, known as **villi**, that change their morphology and decrease in height from the duodenum to the ileum. The submucosa displays spiral folds, **plicae circulares** (valves of Kerckring).

A. Mucosa

The **mucosa** presents **villi**, evaginations of the epithelially covered **lamina propria**.

1. Epithelium

The **simple columnar epithelium** consists of **goblet**, **surface absorptive**, and **DNES cells**. The number of goblet cells increases from the duodenum to the ileum.

2. Lamina Propria

The **lamina propria**, composed of **loose connective tissue**, houses glands, known as the **crypts of Lieberkühn**, that extend to the muscularis mucosae. The cells composing these glands are **goblet cells**, **columnar cells**, and, especially at the base, **Paneth cells**, **DNES cells**, and **regenerative cells**. An occasional **caveolated cell** may also be noted. A central **lacteal**, a blindly ending lymphatic vessel, **smooth muscle cells**, **blood vessels**, solitary **lymphatic nodules**, and **lymphoid cells** are also present. **Lymphatic nodules**, with **M cell** epithelial caps, are especially abundant as **Peyer's patches** in the ileum.

3. Muscularis Mucosae

The **muscularis mucosae** consists of an **inner circular** and an **outer longitudinal** layer of **smooth muscle**.

B. Submucosa

The **submucosa** is not unusual except in the **duodenum**, where it contains **Brunner's glands**. Meissner's submucosal plexus is also present in all three regions of the small intestine.

C. Muscularis Externa

The **muscularis externa** is composed of the usual **inner circular** and **outer longitudinal** layers of **smooth muscle**, with **Auerbach's myenteric plexus** intervening.

D. Serosa

The duodenum is covered by **serosa** and **adventitia**, whereas the jejunum and ileum are covered by a serosa.

IV. LARGE INTESTINE

The **large intestine** is composed of the **appendix**, the **cecum**, the **colon** (**ascending**, **transverse**, and **descending**), the **rectum**, and the **anal canal**. The appendix and anal canal are described separately, although the remainder of the large intestine presents identical histologic features.

A. Colon

1. Mucosa

The **mucosa** presents no specialized folds. It is thicker than that of the small intestine.

a. Epithelium

The **simple columnar epithelium** has goblet cells and surface absorptive cells.

b. Lamina Propria

The **crypts of Lieberkühn** of the **lamina propria** are longer than those of the small intestine. They are composed of numerous **goblet cells**, a few **DNES cells**, and **regenerative cells**. **Lymphatic nodules** are frequently present.

c. Muscularis Mucosae

The **muscularis mucosae** consists of **inner circular** and **outer longitudinal smooth muscle** layers.

2. Submucosa

The **submucosa** resembles that of the jejunum.

3. Muscularis Externa

The **muscularis externa** is composed of **inner circular** and **outer longitudinal smooth muscle** layers. The outer longitudinal muscle is modified into **teniae coli**, three flat ribbons of longitudinally arranged smooth muscles. These are responsible for the formation of **haustra coli** (sacculations). **Auerbach's plexus** occupies its position between the two layers.

4. Serosa

The colon possesses both **serosa** and **adventitia**. The serosa presents small, fat-filled pouches, the **appendices epiploicae**.

B. Appendix

The **lumen** of the **appendix** is usually stellate shaped, and it may be obliterated. The **simple columnar epithelium** covers a **lamina propria** rich in **lymphatic nodules** and some **crypts of Lieberkühn**. The **muscularis mucosae**, **submucosa**, and **muscularis externa** conform to the general plan of the digestive tract. It is covered by a **serosa**.

C. Anal Canal

The **anal canal** presents longitudinal folds, **anal columns**, which become joined at the orifice of the anus to form **anal valves**, and intervening **anal sinuses**. The epithelium changes from the **simple columnar** of the rectum, to **simple cuboidal** at the **anal valves**, to **stratified squamous** distal to the anal valves, to **epidermis** at the orifice of the anus. **Circumanal glands**, **hair follicles**, and **sebaceous glands** are present here. The **submucosa** is rich in vascular supply. The **muscularis externa** forms the internal anal sphincter muscle. An **adventitia** connects the anus to the surrounding structures.

CHAPTER 15

DIGESTIVE SYSTEM III

CHAPTER OUTLINE

GRAPHICS

Graphic 15-1 Pancreas p. 424
Graphic 15-2 Liver p. 425

TABLES

Table 15-1 Enzymes Produced by the Acinar Cells of the Pancreas p. 417
Table 15-2 Hormones Produced by the Cells of the Islets of Langerhans p. 418
Table 15-3 The Classes of Lipoproteins p. 421

PLATES

Plate 15-1 Salivary Glands p. 426
Figure 1 Parotid gland
Figure 2 Sublingual gland
Figure 3 Sublingual gland
Figure 4 Submandibular gland
Plate 15-2 Pancreas p. 428
Figure 1 Pancreas. Human
Figure 2 Pancreas. Human
Figure 3 Pancreas
Figure 4 Islets of Langerhans
Plate 15-3 Liver p. 430
Figure 1 Liver
Figure 2 Liver
Figure 3 Liver
Figure 4 Liver
Plate 15-4 Liver, Gallbladder p. 432
Figure 1 Liver
Figure 2 Liver
Figure 3 Gallbladder. Human
Figure 4 Gallbladder. Human
Plate 15-5 Salivary Gland Electron Microscopy (EM) p. 434
Figure 1 Sublingual gland. Human (EM)
Plate 15-6 Liver Electron Microscopy (EM) p. 436
Figure 1 Liver (EM)
Plate 15-7 Islet of Langerhans Electron Microscopy (EM) p. 437
Figure 1 Islet of Langerhans (EM)
Review Plate 15-1 p. 438
Figure 1 Sublingual gland. Human. Paraffin section.
Figure 2 Parotid gland. Human. Paraffin section.
Figure 3 Pancreas. Islet of Langerhans. Human. Paraffin section
Figure 4 Pancreas. Human. Paraffin section.
Review Plate 15-2 p. 440
Figure 1 Liver. Human. Paraffin section. Best Carmine. Glycogen stain.
Figure 2 Liver. Human. Paraffin section. Trichrome stain
Figure 3 Liver. Dog. Paraffin section. Injected with India ink
Figure 4 Gallbladder. Human. Paraffin section

The major **glands of the digestive system** are located outside the wall of the alimentary canal but are connected to its lumen via ducts. These glands include the major salivary glands, pancreas, and liver.

Major Salivary Glands

The three pairs of **major salivary glands**, **parotid**, **submandibular**, and **sublingual**, produce about 1 L of saliva per day, approximately 95% of the daily salivary secretion that they deliver into the oral cavity.

- Salivary glands possess a secretory component that is responsible for the formation of **primary saliva** (**isotonic saliva**), which is modified by the initial portion of the **duct** system (**striated ducts**) to form the **secondary saliva**.
- Saliva is a **hypotonic** solution whose functions include lubrication and cleansing of the oral cavity (and reducing bacterial flora by the **lysozyme**, **lactoferrin**, **peroxidases**, histidine-rich proteins, and **immunoglobulin A** [**IgA**] that it contains), initial digestion of carbohydrates by **salivary amylase**, and assisting in the process of **taste** (by dissolving food substances).
    - Saliva also acts as a buffer due to its contents of bicarbonates produced by cells of the striated duct.
- The parotid gland produces **serous secretions**, whereas the submandibular and sublingual glands manufacture **mixed secretions** (a combination of serous and mucous saliva).

Pancreas

The **pancreas** is a mixed gland, in that it has exocrine and endocrine functions (see Graphic 15-1). It has a flimsy connective tissue **capsule** that provides slender septa that acts as a conduit for the blood vessels that enter and leave the gland as well as for the system of ducts that deliver the secretions from the exocrine portion of the gland into the duodenum.

Every day, the **exocrine pancreas** produces approximately 1 L of an alkaline fluid rich in digestive enzymes and proenzymes, which is delivered to the duodenum via the pancreatic duct.

- **Enzymes** are manufactured by the acinar cells (see Table 15-1, which lists these enzymes and their function), whereas the **alkaline fluid** is released by **centroacinar cells** and cells of the **intercalated ducts**.
    - The pancreas, unlike the salivary glands, does not possess striated ducts.
- The release of the enzymes and alkaline fluid is intermittent and may be

delivered independent of each other. Release is controlled by the hormones of the **DNES cells** of the epithelial lining of the alimentary tract mucosa (**cholecystokinin** and **secretin)** as well as by **acetylcholine** released by nerve cells of the enteric nervous system.

Table 15-1 Enzymes Produced by the Acinar Cells of the Pancreas*

Enzymes	Function
Trypsinogen†	As trypsin: converts proenzymes into active enzymes; cleaves dietary proteins present in the chyme
Chymotrypsinogen	As chymotrypsin: cleaves dietary proteins present in the chyme
Carboxypeptidase	Cleaves peptide bonds at the carboxyl terminus of a protein
Aminopeptidase	Cleaves peptide bonds at the amino terminus of a protein
Amylase	Cleaves carbohydrates
Lipase	Digests lipids liberating free fatty acids
DNase (deoxyribonuclease)	Hydrolyses phosphodiester links of the deoxyphosphate backbone of DNA
RNase (ribonuclease)	Hydrolyses phosphodiester links of the phosphate backbone of RNA
Elastase	Digests elastic fibers

*Some of these are proenzymes that are activated in the lumen of the duodenum by trypsin.

†Trypsinogen and chymotrypsinogen are activated by enterokinases present on the microvilli of the surface absorptive cells forming trypsin and chymotrypsin, respectively.

The **endocrine** pancreas is composed of 1 to 2 million scattered spherical aggregates of richly vascularized cords of endocrine cells, known as **islets of Langerhans**. Five cell types are present in these structures:

- **α cells**, producing **glucagon**;
- **β cells**, manufacturing **insulin**;
- **G cells**, producing **gastrin**;
- **δ cells**, manufacturing **somatostatin**;
- **PP cells**, secreting **pancreatic polypeptide**; and
- **ϵ cells** secreting **ghrelin** (see Table 15-2).

Table 15-2 Hormones Produced by the Cells of the Islets of Langerhans

Cells	Percent of Total	Hormone	Molecular Weight (Da)	Function
β cell	70%	Insulin	6,000	Decreases blood glucose level by inducing the uptake, storage, and glycolysis of glucose; stimulates formation of glycerol; hinders lipid digestion by adipocytes
α cell	20%	Glucagon	3,500	Decreases blood glucose level; induces glycogenolysis and gluconeogenesis
δ_1 cell	5%	Somatostatin	1,640	Inhibits hormone release from other cells of the islet of Langerhans; inhibits enzyme release by acinar cells of the pancreas; reduces smooth muscle activity of the digestive tract and gallbladder
δ_2 cell	2%	VIP (vasoactive intestinal peptide)	3,800	Stimulates glycogenolysis; reduces smooth muscle activity of the digestive tract; modulates H_2O and ion movements in intestinal epithelial cells
PP cell	1%	Pancreatic polypeptide	4,200	Inhibits secretory activity of the exocrine pancreas
G cell	1%	Gastrin	2,000	Induces HCl manufacture by parietal cells of the stomach
ε cell	1%	Ghrelin	3,000	Induces hunger sensations; decreases smooth muscle contraction of the alimentary canal

Liver

The **liver** is the largest gland of the body. It performs a myriad of functions, many of which are *not* glandular in nature (see Graphic 15-2). It is believed that the parenchymal cells of the liver, known as **hepatocytes**, have a life span of about 5 months and they are capable of performing each of the approximately 100 different functions of the liver. The liver is surrounded by a dense irregular collagenous connective tissue capsule, **Glisson's capsule**. At the **porta hepatis**, connective tissue elements derived from Glisson's capsule enter the substance of the liver, ferrying **blood vessels** and bile-carrying **hepatic ducts** in and out of the liver and subdividing the liver into **lobes** and **lobules**. The liver receives all of the blood that leaves the alimentary canal and the spleen via the **portal vein**. Additionally, approximately 25% of its blood supply is derived from the two **hepatic arteries**, direct branches of the abdominal aorta that bring oxygenated blood into the liver. Blood is drained from the liver via the **hepatic veins**, tributaries of the inferior vena cava.

- Since each hepatocyte is bordered by a vascular **sinusoid**, liver cells can absorb toxic materials and by-products of digestion, which they detoxify and store for future use.
- **Hepatic sinusoids** receive oxygen-rich blood from branches of the **hepatic**

artery and nutrient-laden blood from branches of the **portal vein**.

- The **sinusoidal lining cells** possess large **fenestrae** that lack diaphragms.
  - They display discontinuities between adjoining cells that, although large, are too small for the passage of blood cells or platelets.
- Monocyte-derived macrophages, known as **Kupffer cells**, participate in the formation of the sinusoidal endothelial lining.
  - Kupffer cells participate in removing defunct red blood cells and other undesirable particulate matter from the bloodstream.

Fat-storing cells (**Ito cells**) are located in the **space of Disse**, the narrow space between the sinusoidal lining cells and the hepatocytes. Ito cells are believed to function in the accumulation and storage of **vitamin A**, but in the case of alcoholic cirrhosis, these cells also manufacture type I collagen, responsible for fibrosis of the liver.

Hepatocytes are arranged in radiating **plates of liver cells** that are arranged in such a fashion that they form hexagonal lobules (2 mm long and 0.7 mm in diameter). These structures are referred to as **classical lobules** (see Graphic 15-2).

- Where three **classical lobules** meet, their slender connective tissue elements merge to form **portal areas** that house branches of the hepatic artery, portal vein, bile duct, and lymph vessel.
- The center of each classical lobule houses a single **central vein**, which receives blood from the numerous hepatic sinusoids, thus forming the beginning of the blood drainage system of the liver.
- Central veins lead to **sublobular veins** that merge with other sublobular veins forming larger veins that eventually drain into the **right** and **left hepatic veins** that deliver their blood into the **inferior vena cava**.

In addition to the classical lobule, two other conceptual lobulations have been suggested for the liver, **portal lobule**, a triangular structure in 2 dimensions, whose three apices are three neighboring central veins (see Graphic 15-2), and **liver acinus** (**of Rappaport)**, a diamond-shaped structure in 2 dimensions, whose long axis connects two adjacent central veins and short axis connects two portal areas (see Graphic 15-2).

- **Portal lobules** were suggested since in a classical lobule, blood flows toward the center of the lobule and bile flows to the periphery of the lobule, whereas in the portal lobule concept, the bile flows to the center of the

lobule.

- **Liver acinus** was suggested to describe blood flow and oxygen supply of the hepatic lobule because it reflects pathological changes in the liver during hypoxia and toxin-induced alterations.
    - Each acinus is subdivided into three more or less equal zones,
        - **zone 3** in the vicinity of the central vein receives the least amount of oxygen,
          zone 1 in the vicinity of the short axis between the two portal areas receives the most oxygen, and
          zone 2 in the region between zones 1 and 3 receives an intermediate amount of oxygen.

Gallbladder

The **gallbladder** is a small, pear-shaped organ that receives as much as 1,200 mL of **bile** from the liver every day. The gallbladder not only stores but also concentrates bile and, in response to the **cholecystokinin** released by the DNES cells of the alimentary tract, forces the bile into the lumen of the duodenum via the cystic and common bile ducts. Bile is a fluid composed of water, electrolytes, cholesterol, phospholipids, **bile salts**, as well as **bilirubin glucuronide.** Bile emulsifies fats, facilitating the action of the enzyme **pancreatic lipase**. The lamina propria of the gallbladder, lined by a simple columnar epithelium, is thrown into highly convoluted folds in the empty gallbladder. These folds disappear on distention. Occasionally, tubuloalveolar mucous glands are present in the wall of the gallbladder.

Histophysiology

I. PANCREAS

Acinar cells of the **exocrine pancreas** secrete digestive enzymes in response to the hormone **cholecystokinin**, released by the **enteroendocrine cells** of the small intestine and by the **acetylcholine released** by nerve cells of the enteric

nervous system. Some of these enzymes are released as proenzymes (chymotrypsin, trypsin, elastase, and carboxypeptidase), and others are released as active enzymes (DNase, RNase, pancreatic lipase, and pancreatic amylase). In response to **secretin** (released by **DNES cells** of the small intestine) and by the **acetylcholine released** by nerve cells of the enteric nervous system, **centroacinar cells** and cells of **intercalated ducts** release a copious amount of an alkaline fluid that is believed to help neutralize and buffer the acidic chyme entering the duodenum from the stomach.

Islets of Langerhans are composed of five different types of cells, each of which is responsible for the secretion of a hormone, the most notable of which are **insulin** and **glucagon**.

II. LIVER AND GALLBLADDER

A. Exocrine Function of the Liver

The liver forms about 1.2 L of **bile** per day, which is its **exocrine secretion**.

- **Bile** is delivered into a system of conduits: **bile canaliculi**; **cholangioles**; **canals of Hering**; **interlobular bile ducts**; **right** and **left hepatic ducts**, which then directs the bile into the **common hepatic duct**; and from there, via the **cystic duct** into the **gallbladder**, a storage organ associated with the liver.
- The release of concentrated bile into the duodenum via the cystic and common bile ducts is regulated by hormones of the DNES cells in the alimentary tract.
- Bile is a green, somewhat viscous fluid composed of water, ions, cholesterol, phospholipids, bilirubin glucuronide, secretory IgA, and bile acids.
    - One of these components, **bilirubin glucuronide**, is a water-soluble conjugate of nonsoluble **bilirubin**, a toxic breakdown product of **hemoglobin**.
    - It is in the **smooth endoplasmic reticulum** (**sER**) of the hepatocytes that detoxification of bilirubin occurs.

B. Endocrine and Other Functions of the Liver

- The liver synthesizes and releases numerous **plasma proteins** and other

plasma components, such as fibrinogen, urea, albumin, prothrombin, and lipoproteins.

- It also manufactures proteins that regulate the transfer and metabolism of **iron**.
- It also stores lipids and glucose and, if necessary, synthesizes glucose from noncarbohydrate sources, a process known as **gluconeogenesis**.
- The liver also manufactures all five classes of lipoproteins (see Table 15-3).
- As indicated in the previous chapter, the liver also **transports** IgA into the bile and, subsequently, into the lumen of the small intestine.
- The liver is also responsible for **detoxification** of various drugs, toxins, metabolic by-products, and chemicals occurring either by the **microsomal mixed-function oxidase** system of the sER or by **peroxidases** of peroxisomes.

Table 15-3 The Classes of Lipoproteins

Lipoprotein Class	Density (g/mL)	Characteristics and Function
Chylomicrons	<0.95	Manufactured in the small intestine and released into the lacteals of the lamina propria as relatively large globules (as large as 500 nm in diameter). Composed of ~2% protein, ~90% triglycerides, ~2% cholesterol, and ~6% phospholipids. The protein moiety enables the chylomicron to be miscible with the aqueous plasma.
VLDL	0.95–1.006	Manufactured in the liver and to a much lesser extent in the small intestine and is modified in the bloodstream by the acquisition of additional proteins. These are much smaller (~60 nm in diameter) than chylomicrons. The blood-circulating enzyme lipoprotein lipase cleaves triglycerides from VLDL.
IDL	1.00–1.019	Is formed in the bloodstream as lipoprotein lipase continues to remove triglycerides from VLDL. It is rich in apolipoprotein E and is about 30 nm in diameter.
LDL	1.019–1.063	Is formed in the bloodstream as IDL loses its apolipoprotein E. LDL is ~20 nm in diameter. They have a relatively high cholesterol content and they are considered to be the principal causative agents of plaque buildup in blood vessels with ensuing cardiovascular disease resulting in death. LDL appears to block quorum sensing in *Staphylococcus aureus* permitting excessive proliferation of the bacteria.
HDL	1.063–1.210	Is manufactured in the liver, is about 12 nm in diameter, and consists of as much as 50% protein, 40% triglyceride, and 15% cholesterol. They transport cholesterol to the liver and to glands synthesizing steroid hormones. HDLs can remove cholesterol from vascular plaques; therefore, high HDL concentration in the blood decreases the possibility of cardiovascular disease.

VLDL, very low density lipoprotein; IDL, intermediate density lipoprotein; LDL, low density lipoprotein; HDL, high density lipoprotein.

C. Kupffer Cells and Ito Cells

Kupffer cells of the liver participate in removing defunct red blood cells and other undesirable particulate matter from the bloodstream. **Fat-storing (Ito)**

cells are believed to function in the accumulation and storage of **vitamin A**, but in the case of alcoholic cirrhosis, these cells also manufacture type I collagen, responsible for fibrosis of the liver.

D. Gallbladder

The **gallbladder** stores and concentrates bile. It releases bile in response to the enteroendocrine cell hormone **cholecystokinin**.

CLINICAL CONSIDERATIONS

Gastrinoma

Gastrinoma is a disease in which the **G cells** of the pancreas undergo **excess proliferation** (frequently cancerous), resulting in an **overproduction of the hormone gastrin**. This hormone is responsible for binding to parietal cells of the stomach, causing them to oversecrete hydrochloric acid with a resultant formation of peptic ulcers in the stomach and the duodenum.

Chronic Pancreatitis

Chronic pancreatitis, chronic inflammation of the pancreas, is caused by a plethora of factors, genetic as well as environmental, most frequently excessive alcohol consumption and, to a lesser extent, obstruction of the pancreatic duct. The pathologic features include injury to the acinar cells of the exocrine pancreas due to the release of a variety of inflammatory pharmaceutical agents by the connective tissue cells. The chronic inflammation induces type I and type III collagen formation with the resultant fibrosis of the organ.

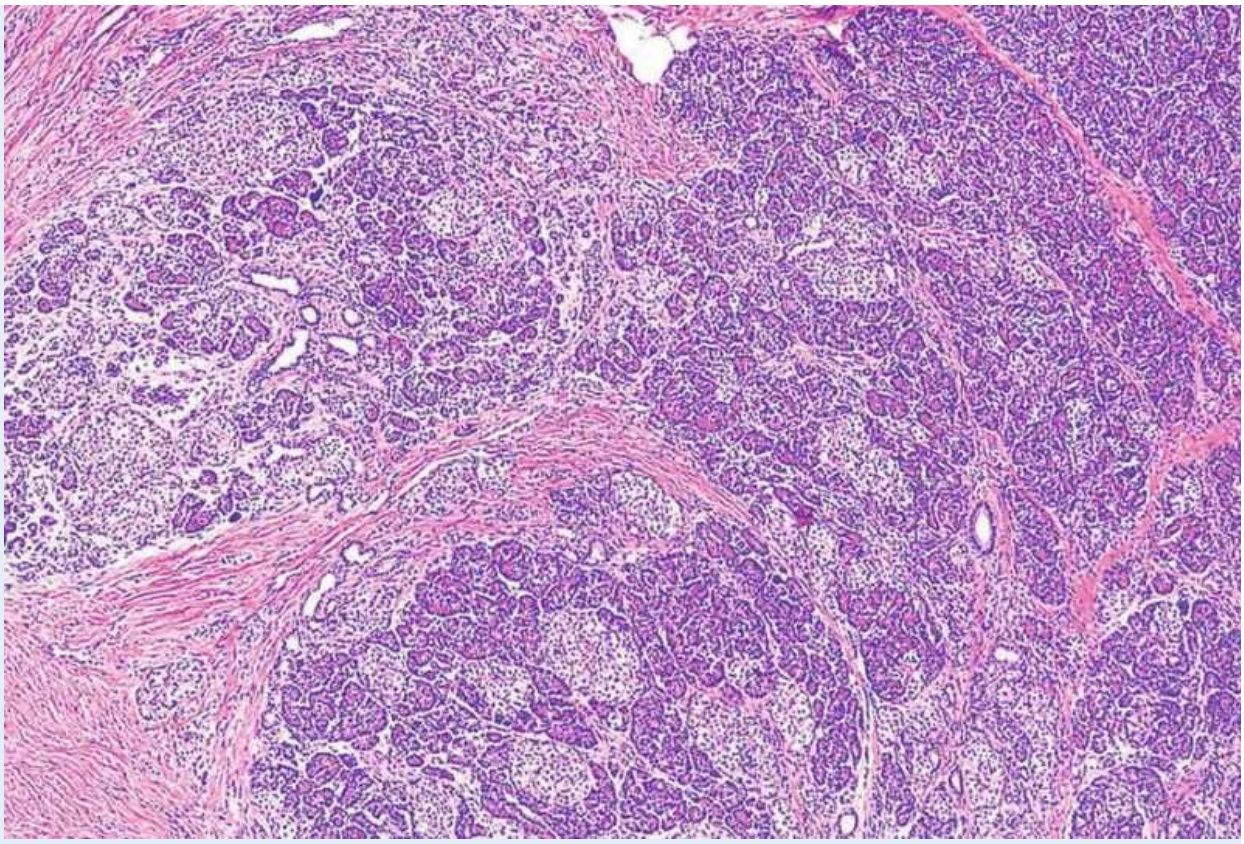

This photomicrograph is of a patient suffering from chronic pancreatitis. Observe that the connective tissue elements are highly exaggerated, the acini are greatly reduced in number, and the islets of Langerhans are very close to each other because of the reduction in acinar population. (Reprinted from Mills SE, et al., eds. Sternberg's Diagnostic Surgical Pathology, 6th ed. Philadelphia: Lippincott Williams & Wilkins, 2015. p. 1585, with permission.)

Kaposi Sarcoma of the Liver

Kaposi sarcoma of the liver is almost solely present in patients with immunodeficient diseases and has been observed in as many as a quarter of the patient population who succumbed to AIDS. Additionally, a Kaposi sarcoma–associated herpesvirus has also been determined to be a causative factor in this disease. The autopsied livers presented with numerous darkened nodules of a soft consistency most of which occupied expanded connective tissue of the intrahepatic biliary tract.

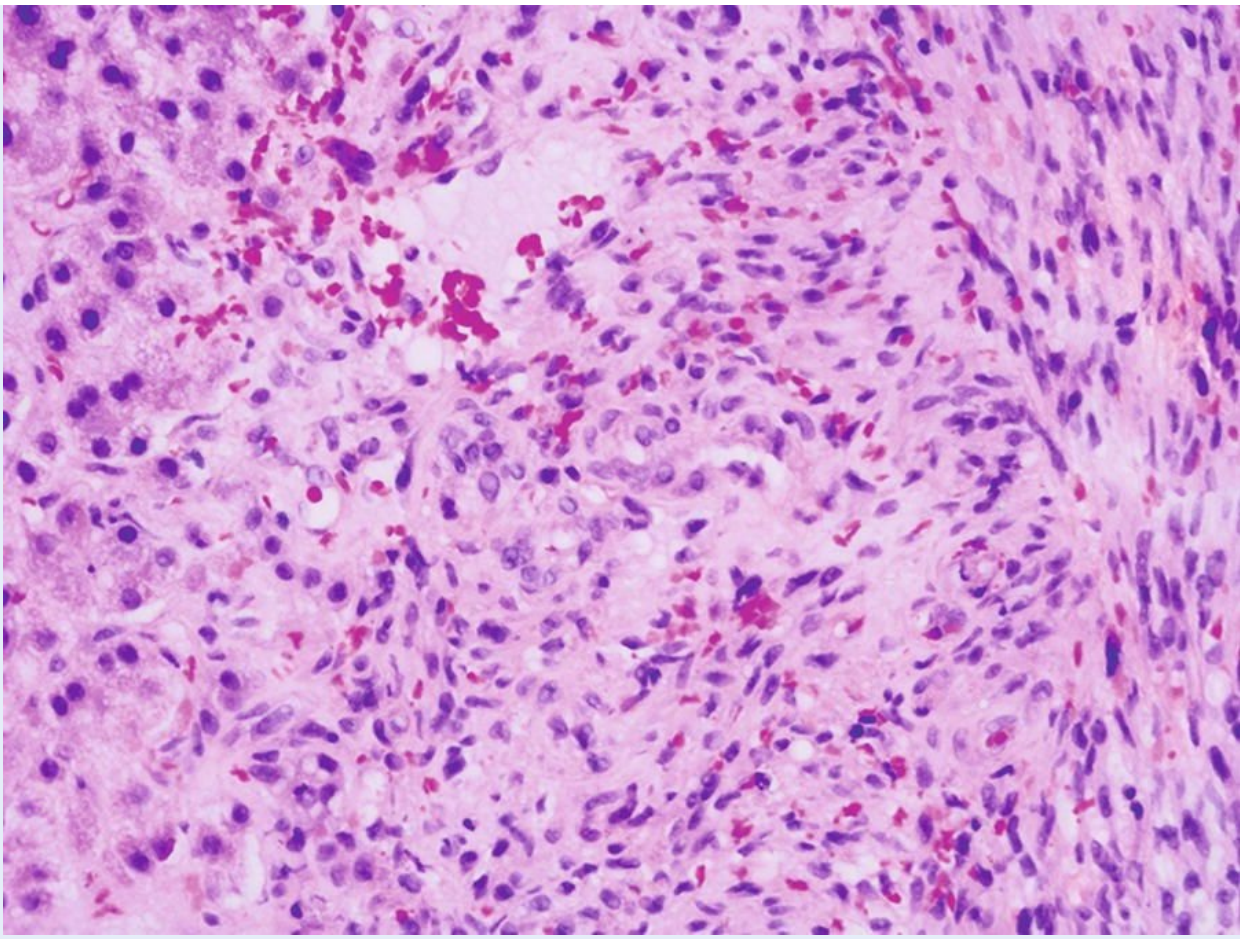

This photomicrograph is of a patient suffering from Kaposi sarcoma of the liver. Observe the presence of relatively normal hepatocytes in the upper left, whereas much of the right-hand side displays the presence of spindle-shaped cells, typical of Kaposi sarcoma cells. An additional typical feature of this disease is the presence of extravasated erythrocytes. (Reprinted from Mills SE, et al., eds. Sternberg's Diagnostic Surgical Pathology, 6th ed. Philadelphia: Lippincott Williams & Wilkins, 2015. p. 1754, with permission.)

Type I Diabetes

Type I (**insulin-dependent**) diabetes mellitus is characterized by **polyphagia** (insatiable hunger), **polydipsia** (unquenchable thirst), and **polyuria** (excessive urination). It usually has a sudden onset before 20 years of age, is distinguished by damage to and destruction of beta cells, and results from a **low level of plasma insulin**.

Type II Diabetes Mellitus

Type II (**non–insulin-dependent**) diabetes mellitus commonly occurs in

overweight individuals over 40 years of age. It does not result from low levels of plasma insulin and is **insulin resistant**, which is a major factor in its pathogenesis. The resistance to insulin is due to decreased binding of insulin to its plasmalemma receptors and to defects in postreceptor insulin action. Type II diabetes is usually controlled by diet.

Hepatitis

Hepatitis is inflammation of the liver and, although it could have various causes such as abuse of alcohol and certain drugs, its most common cause is one of the five types of hepatitis viruses, denoted by the first five letters of the alphabet, A through E.

- **Hepatitis A** is usually spread by poor hygiene (fecal-oral route and contaminated water) as well as by sexual contact. Usually, there are no symptoms and the patient recovers and does not become a carrier.
- **Hepatitis B**, a more serious condition than hepatitis A, is usually transmitted by body fluids and, in case of drug addicts, by the sharing of needles. Patients can become carriers of the virus, and in 10% of the patients, the condition may become chronic, leading to cirrhosis and cancer of the liver. In the past.
- **Hepatitis C** was transmitted by blood transfusions, but screening has almost completely eradicated that route, and now, it is transmitted mostly by shared needles among drug addicts. About three-quarters of people who have the hepatitis C virus will reach the chronic stage, and of these, 20% to 25% will develop cirrhosis and then liver cancer.
- **Hepatitis D** is also transmitted by the sharing of needles and is always accompanied by hepatitis B. The double infection is a more severe condition.
- **Hepatitis E** is spread by the fecal-oral route and is responsible for epidemics, but mostly in underdeveloped countries. Neither chronic nor carrier states are present with this form of the hepatitis virus.

Universal vaccination is recommended to protect the population from hepatitis B, and this has the added benefit of protection against hepatitis D; it is recommended that travelers to underdeveloped countries where hepatitis A is prevalent be vaccinated against hepatitis A. There are no vaccines currently available against hepatitis C or E.

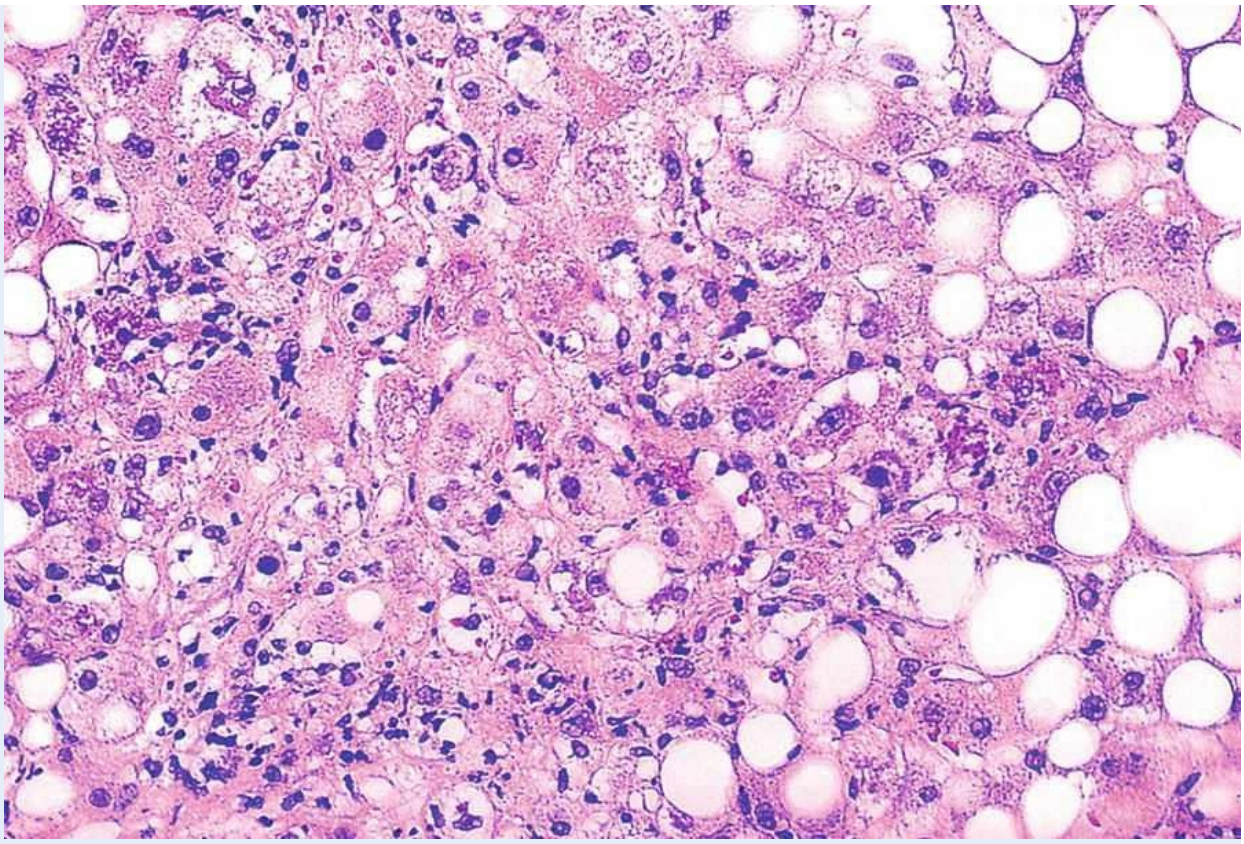

This photomicrograph is of a patient suffering from acute alcohol-induced hepatitis. Observe that the specimen presents some of the earliest histopathological signs of alcohol-induced hepatitis, namely, macrovascular fatty changes, Mallory hyalin, and the infiltration by neutrophils. (Reprinted from Mills SE, et al., eds. Sternberg's Diagnostic Surgical Pathology, 5th ed. Philadelphia: Lippincott Williams & Wilkins, 2010. p. 1513, with permission.)

Jaundice (Icterus)

Jaundice (icterus) is characterized by excess bilirubin in the blood and deposition of **bile pigment** in the skin and sclera of the eyes, resulting in a yellowish appearance. It may be hereditary or due to pathologic conditions such as excess destruction of red blood cells (**hemolytic jaundice**), liver dysfunction, and obstruction of the biliary passages (**obstructive jaundice**).

Gallstones (Biliary Calculi)

Gallstones (biliary calculi) are concretions, usually of fused crystals of **cholesterol** that form in gallbladder or bile duct. They may accumulate to such an extent that the cystic duct is blocked, thus preventing emptying of the gallbladder, and they may require surgical removal if less invasive methods fail

to dissolve or pulverize them. If the obstruction occurs in an abrupt manner due to the gallstones, the gallbladder can rapidly become inflamed, a condition known as **chronic cholecystitis**.

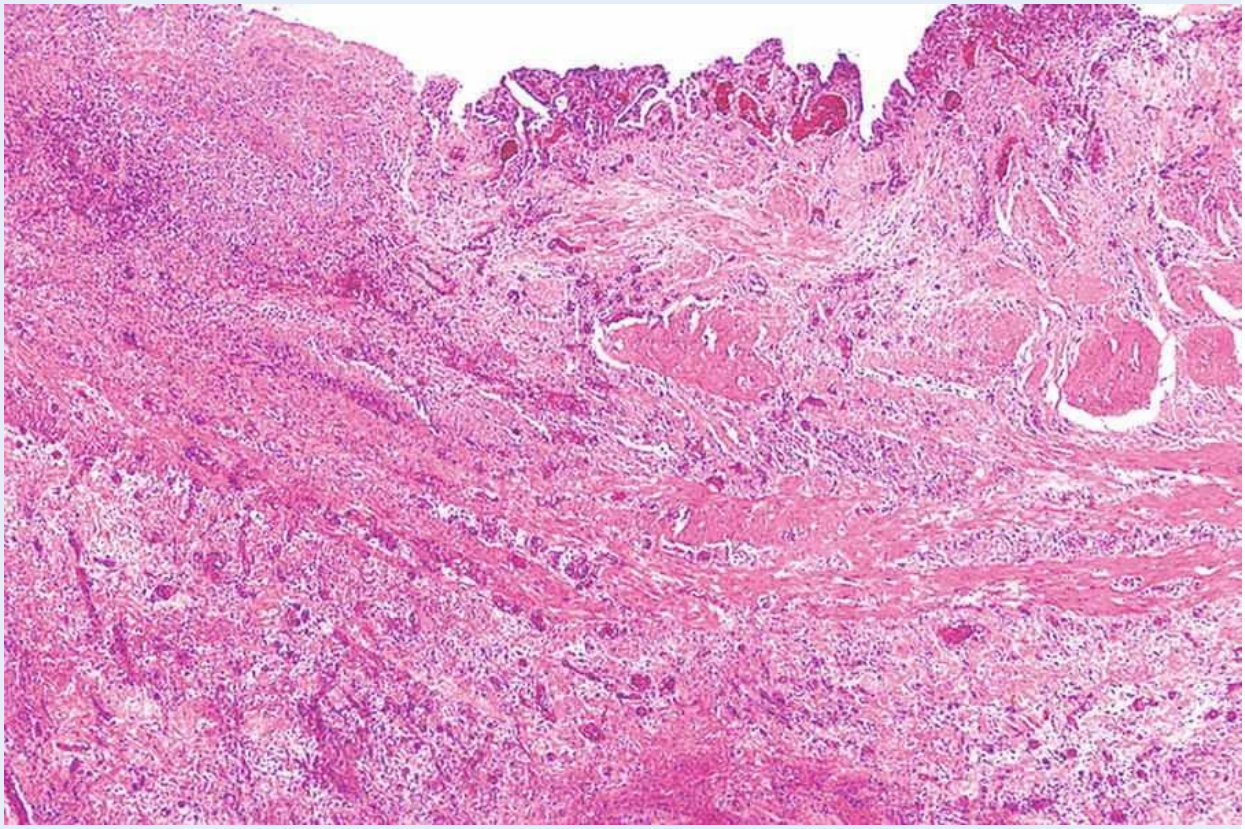

This photomicrograph is from a gallbladder whose cystic duct was obstructed by the presence of gallstones resulting in acute cholecystitis. Observe that much of the luminal surface of the mucosa lacks an epithelial lining and that the lamina propria is edematous. Moreover, the adventitia is thicker than normal. (Reprinted from Mills SE, et al., eds. Sternberg's Diagnostic Surgical Pathology, 6th ed. Philadelphia: Lippincott Williams & Wilkins, 2015. p. 1777, with permission.)

GRAPHIC 15-1 Pancreas

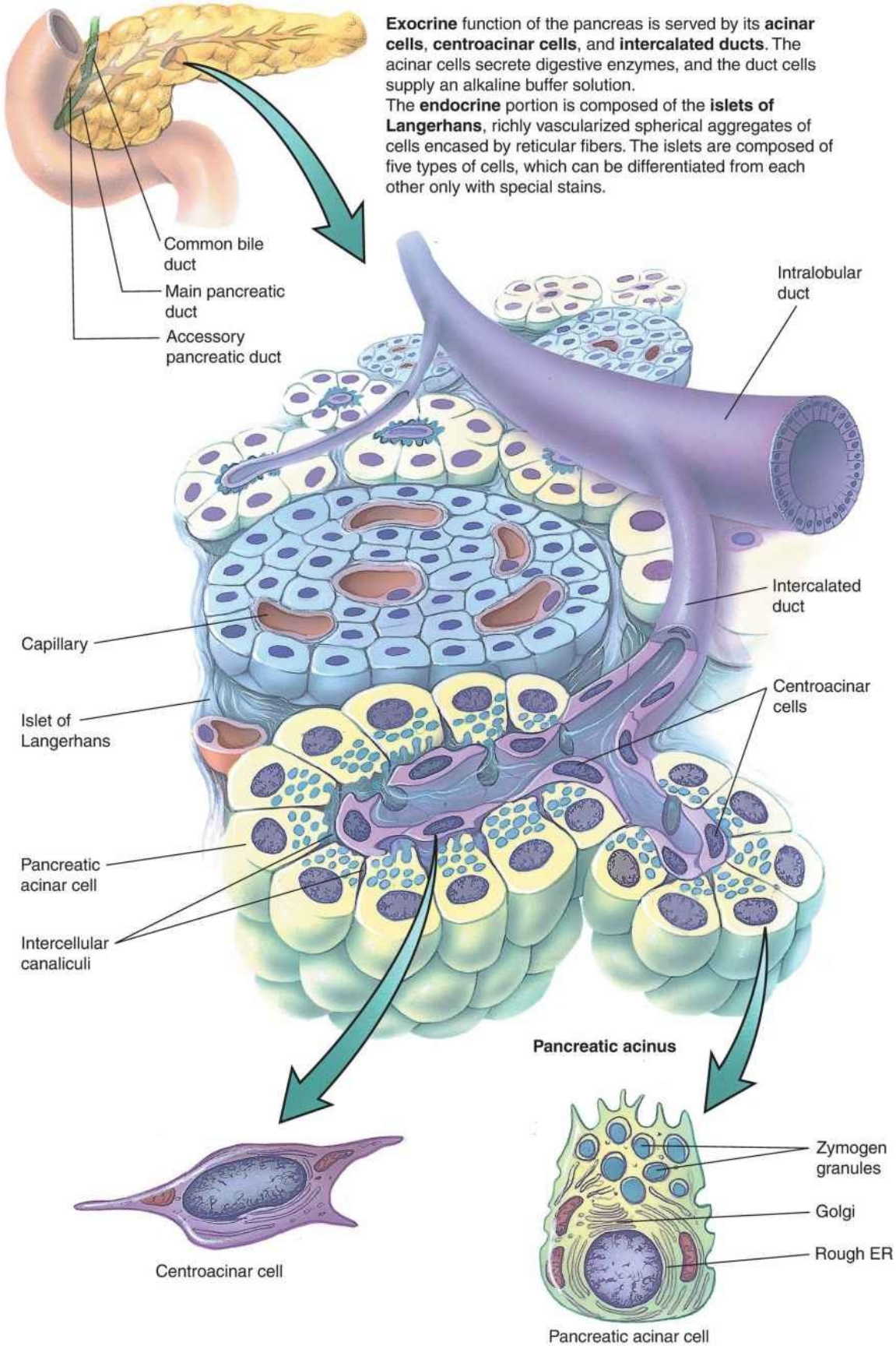
Exocrine function of the pancreas is served by its acinar cells, centroacinar cells, and intercalated ducts. The acinar cells secrete digestive enzymes, and the duct cells supply an alkaline buffer solution.
The endocrine portion is composed of the islets of Langerhans, richly vascularized spherical aggregates of cells encased by reticular fibers. The islets are composed of five types of cells, which can be differentiated from each other only with special stains.
Common bile duct
Main pancreatic duct
Accessory pancreatic duct
Intralobular duct
Intercalated duct
Capillary
Islet of Langerhans
Centroacinar cells
Pancreatic acinar cell
Intercellular canaliculi
Pancreatic acinus
Centroacinar cell
Zymogen granules
Golgi
Rough ER
Pancreatic acinar cell

GRAPHIC 15-2 Liver

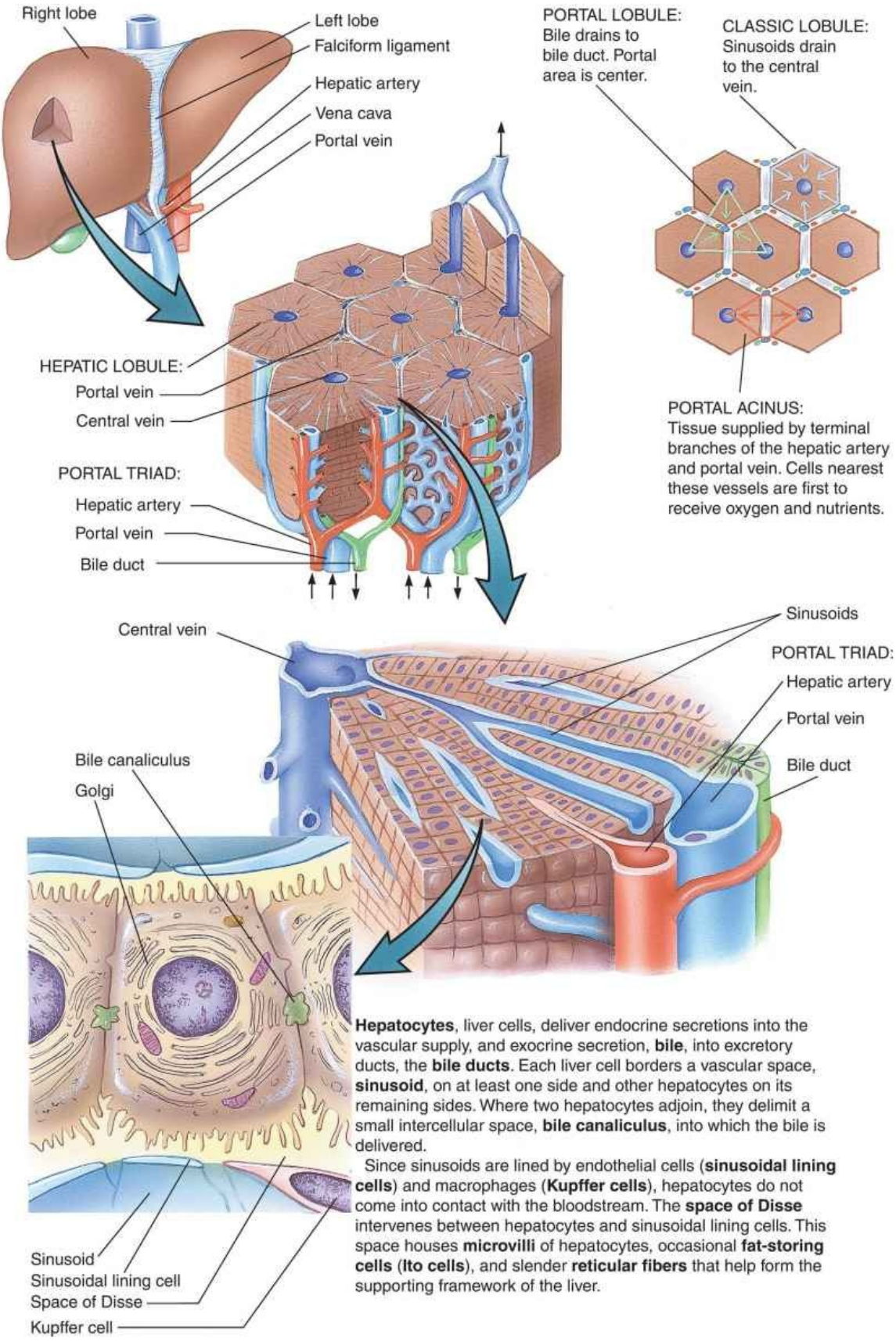

Hepatocytes, liver cells, deliver endocrine secretions into the vascular supply, and exocrine secretion, **bile**, into excretory ducts, the **bile ducts**. Each liver cell borders a vascular space, **sinusoid**, on at least one side and other hepatocytes on its remaining sides. Where two hepatocytes adjoin, they delimit a small intercellular space, **bile canaliculus**, into which the bile is delivered.

Since sinusoids are lined by endothelial cells (**sinusoidal lining cells**) and macrophages (**Kupffer cells**), hepatocytes do not come into contact with the bloodstream. The **space of Disse** intervenes between hepatocytes and sinusoidal lining cells. This space houses **microvilli** of hepatocytes, occasional **fat-storing cells** (**Ito cells**), and slender **reticular fibers** that help form the supporting framework of the liver.

PLATE 15-1 Salivary Glands

FIGURE 1 Parotid gland. Monkey. Plastic section. ×132.

The parotid gland is purely serous, with a connective tissue capsule sending **trabeculae** (T) into the substance of the gland, subdividing it into **lobules** (Lo). Slender connective tissue sheets penetrate the lobules, surrounding small **blood vessels** (BV) and **intralobular ducts** (iD). **Interlobular ducts** (ID) are surrounded by increased amounts of **connective tissue** (CT) and large blood vessels. Observe that the **acini** (Ac) are closely packed within each lobule. *Inset*. **Parotid gland. Monkey. Plastic section.** ×540. Note that the round **nuclei** (N) of these serous acini are basally located. The lateral cell membranes (*arrows*) are not clearly visible, nor are the lumina of the acini. Observe the slender sheets of connective tissue (*arrowheads*) investing each acinus.

FIGURE 2 Sublingual gland. Monkey. Plastic section. ×270.

The sublingual gland is a mixed gland in that it produces both serous and mucous secretory products. The **mucous acini** (MA) possess dark **nuclei** (N) that are flattened against the basal cell membrane. Moreover, the cytoplasm is filled with a frothy-appearing material, representing the viscous secretory product. Many of the mucous acini are capped by serous cells, forming a crescent-shaped cap, the **serous demilune** (SD). The sublingual gland is subdivided into lobes and lobules by **connective tissue septa** (CT) that act as the supporting network for the nerves, vessels, and ducts of the gland. The *boxed area* is presented at a higher magnification in Figure 3.

FIGURE 3 Sublingual gland. Monkey. Plastic section. ×540.

This photomicrograph is a higher magnification of the *boxed area* of Figure 2. The flattened, dark **nuclei** (N) of the mucous acini are clearly evident as they appear to be pressed against the basal cell membrane. Observe that much of the cytoplasm is occupied by small, mucin-containing vesicles (*arrows*), that the

lateral cell membrane (*arrowheads*) is evident, and that the **lumen** (L) is usually identifiable. **Serous demilunes** (SD) are composed of serous-producing cells whose **nuclei** (N) are round to oval in morphology. Note also that the lateral cell membranes are not distinguishable in serous cells.

FIGURE 4 Submandibular gland. Monkey. Plastic section. ×132.

The submandibular gland also produces a mixed type of secretion; however, unlike in the sublingual gland, serous acini predominate. **Serous** (SA) and **mucous acini** (MA) are easily distinguishable from each other, but most mucous units display a cap of serous demilunes. Moreover, the submandibular gland is characterized by an extensive system of **ducts** (D), recognizable by their pale cytoplasm, comparatively large **lumina** (L), and round nuclei. This gland is also subdivided into lobes and lobules by **connective tissue septa** (CT). *Inset*. **Submandibular gland. Monkey. Plastic section.** ×540. Note the granular appearance of the cells comprising the **serous demilune** (SD) in contrast with the “frothy”-appearing cytoplasm of the **mucous acinus** (MA).

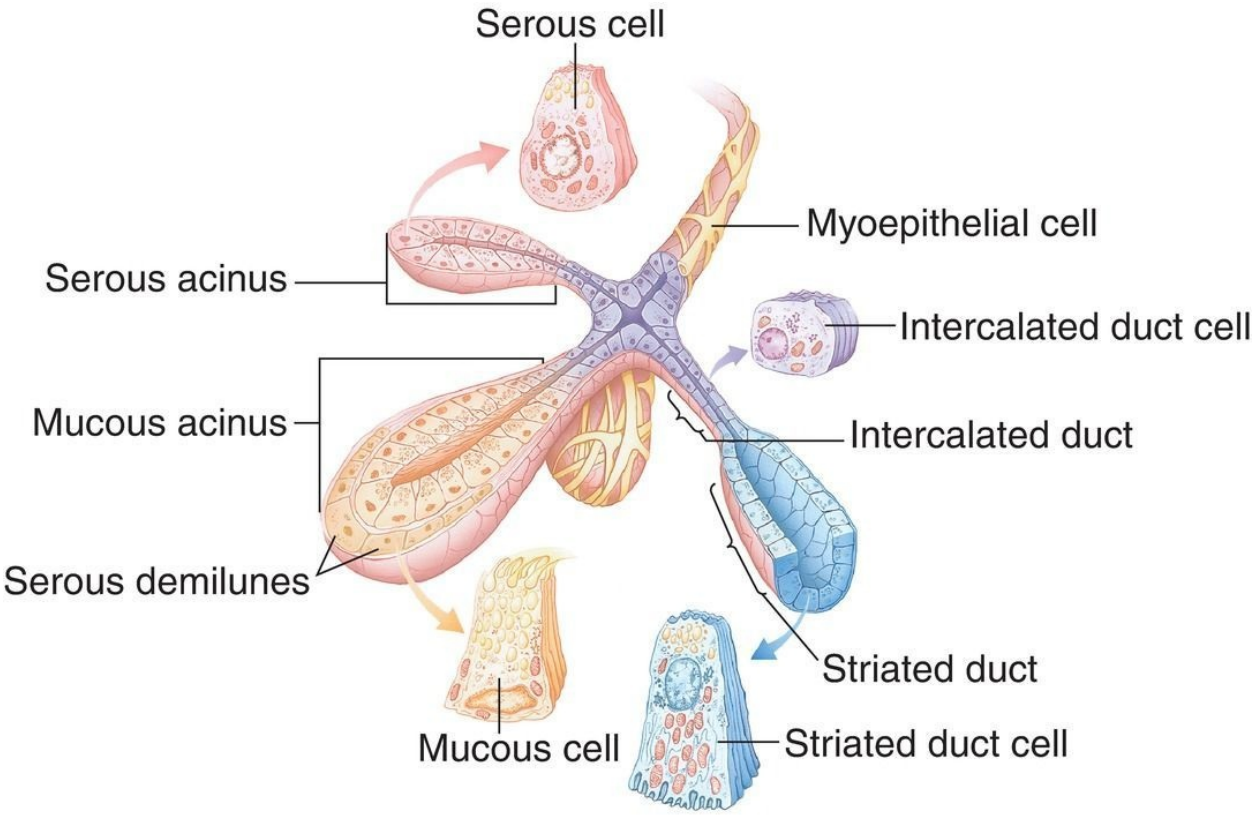

Salivary glands

KEY					
Ac	acinus	**ID**	interlobular duct	**SA**	serous acini
BV	blood vessel	**L**	lumen	**SD**	serous demilune
CT	connective tissue	**Lo**	lobule	**T**	trabeculae
D	duct	**MA**	mucous acini		
iD	intralobular duct	**N**	nucleus		

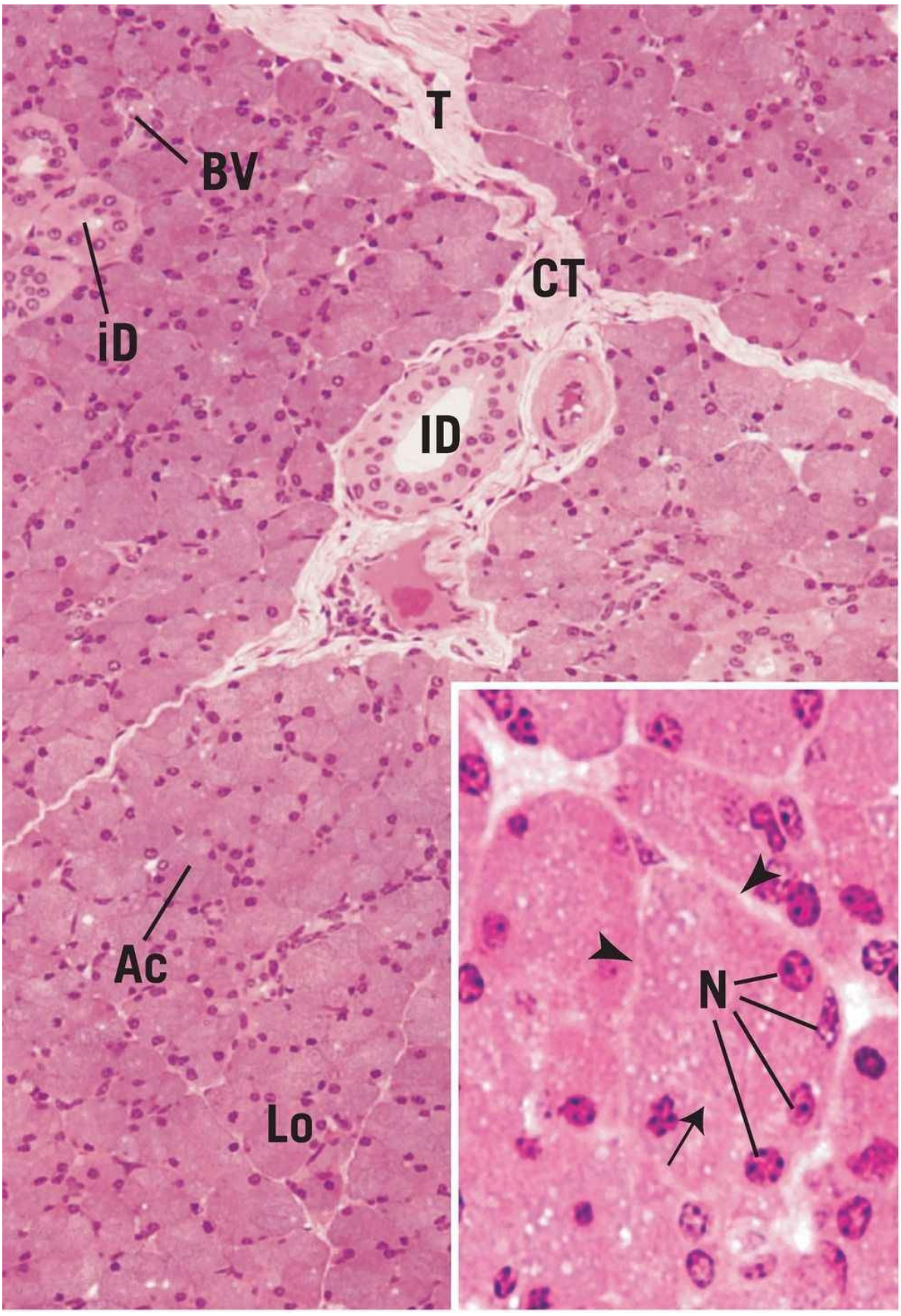
T
BV
iD
CT
ID
Ac
Lo
N

FIGURE 1

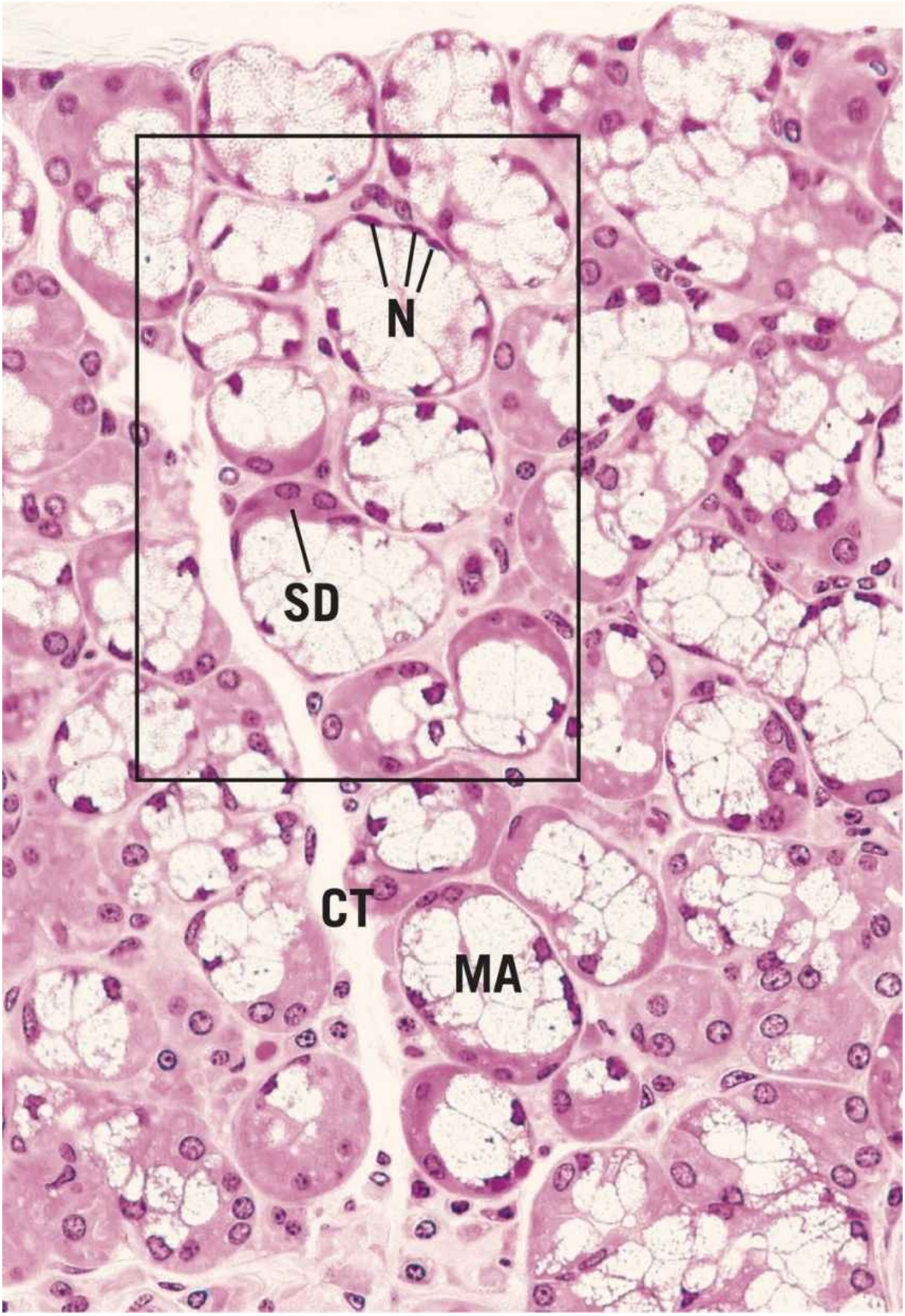
N
SD
CT
MA

FIGURE 2

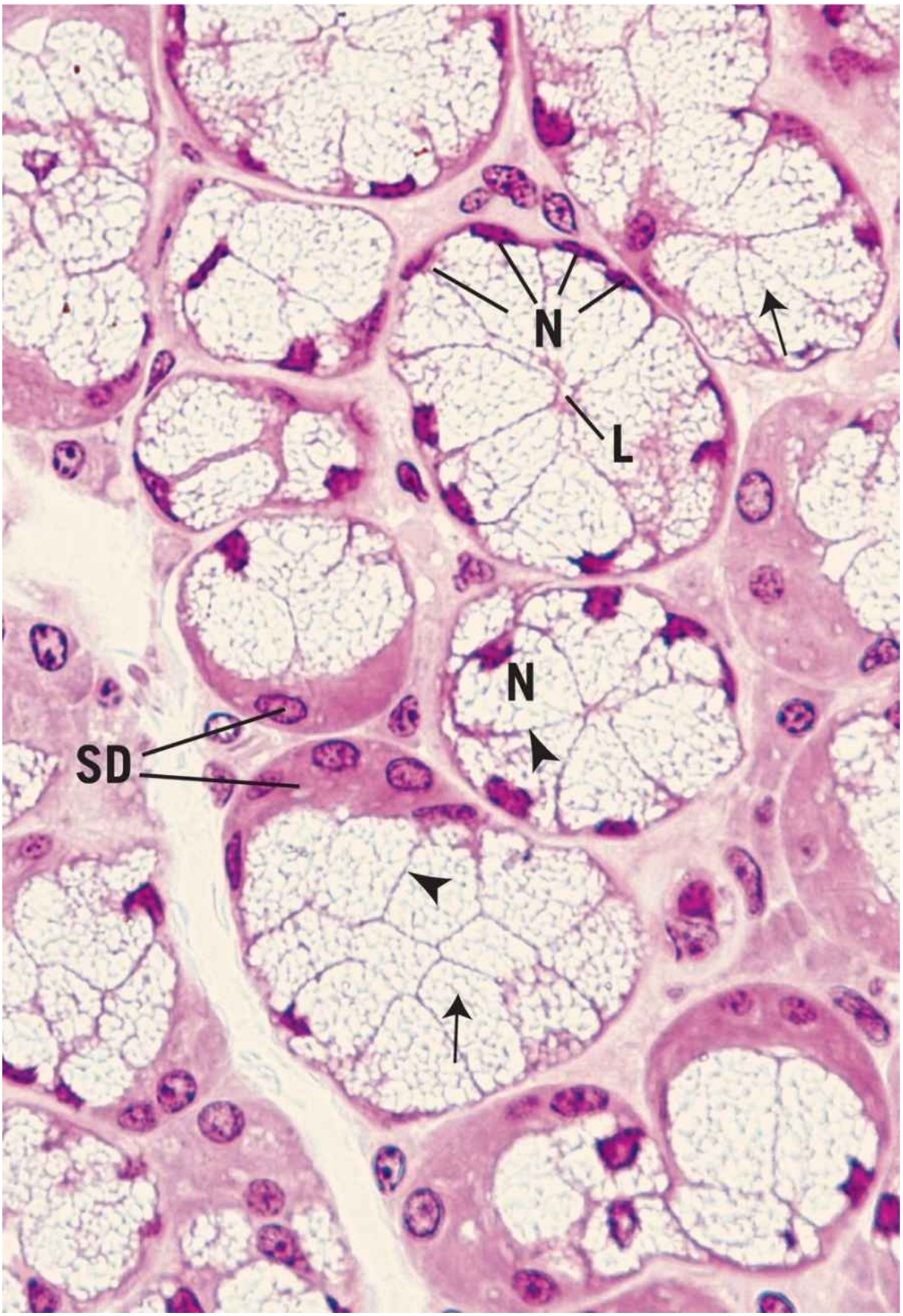
N
L
N
SD

FIGURE 3

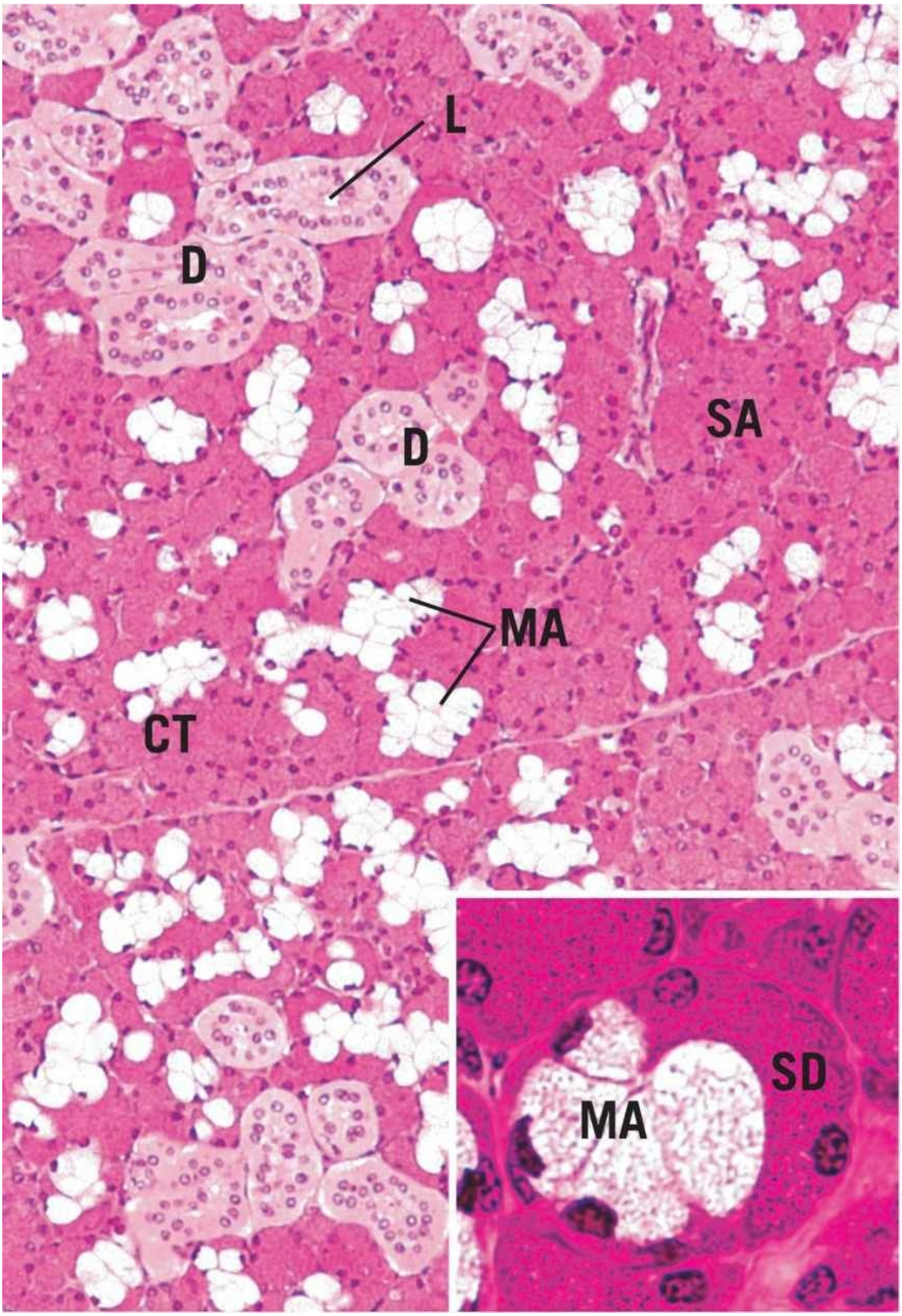
L
D
D
SA
MA
CT
SD
MA

FIGURE 4

PLATE 15-2 Pancreas

FIGURE 1 Pancreas. Human. Paraffin section. ×132.

The pancreas is a complex gland since it has both exocrine and endocrine components. The exocrine portion comprises the bulk of the organ as a compound tubuloalveolar gland, secreting a serous fluid. The gland is subdivided into lobules by **connective tissue septa** (CT). Each **acinus** (Ac) is composed of several pyramid-shaped cells, possessing round nuclei. Cells located in the center of the acinus, **centroacinar cells** (CA), form the smallest ducts of the gland. The endocrine portion of the pancreas is composed of small, spherical clumps of cells, **islets of Langerhans** (IL), which are richly endowed by capillaries. These islets of Langerhans are haphazardly scattered among the serous acini of the pancreas. The *boxed area* is presented at a higher magnification in Figure 2.

FIGURE 2 Pancreas. Human. Paraffin section. ×270.

This photomicrograph is a higher magnification of the *boxed area* of Figure 1. Note that the **connective tissue septa** (CT), while fairly extensive in certain regions, are quite slender in the interlobular areas. The trapezoidal morphologies of individual cells of the serous acini are clearly evident in fortuitous sections (*arrow*). Observe also the **centroacinar cells** (CA), located in the center of acini, which represent the smallest units of the pancreatic duct system.

FIGURE 3 Pancreas. Monkey. Plastic section. ×540.

With the use of plastic sections, the morphology of the pancreatic acinus is well defined. Observe that in fortuitous sections, the acinus resembles a pie, with the individual cells clearly delineated (*arrows*). The **nucleus** (N) of each trapezoid-shaped cell is round and the basal cytoplasm (*arrowhead*) is relatively

homogeneous, whereas the apical cytoplasm is packed with **zymogen granules** (ZG). **Centroacinar cells** (CA) may be recognized both by their locations and by the pale appearance of their nuclei. *Inset*. **Pancreas. Monkey. Plastic section.** ×540. Observe the **centroacinar cell** (CA), whose pale nucleus is readily differentiated from the surrounding acinar cell nuclei.

FIGURE 4 Islets of Langerhans. Monkey. Plastic section. ×270.

The **islets of Langerhans** (IL), the endocrine portion of the pancreas, are a more or less spherical configuration of cells randomly scattered throughout the exocrine portion of the gland. As such, each islet is surrounded by serous **acini** (Ac). The islets receive their rich **blood supply** (BV) from the **connective tissue elements** (CT) of the exocrine pancreas. *Inset*. **Islets of Langerhans. Monkey. Plastic section.** ×540. Observe the rich vascularity of the islets of Langerhans, as evidenced by the presence of **erythrocyte** (RBC)-engorged blood vessels. Although each islet is composed of A, B, C, and D cells, they can only be distinguished from each other by the use of special stains. However, it should be noted that in the human, B cells are the most populous and are usually located in the center of the islet, whereas A cells are generally found at the periphery. This situation is reversed in the monkey.

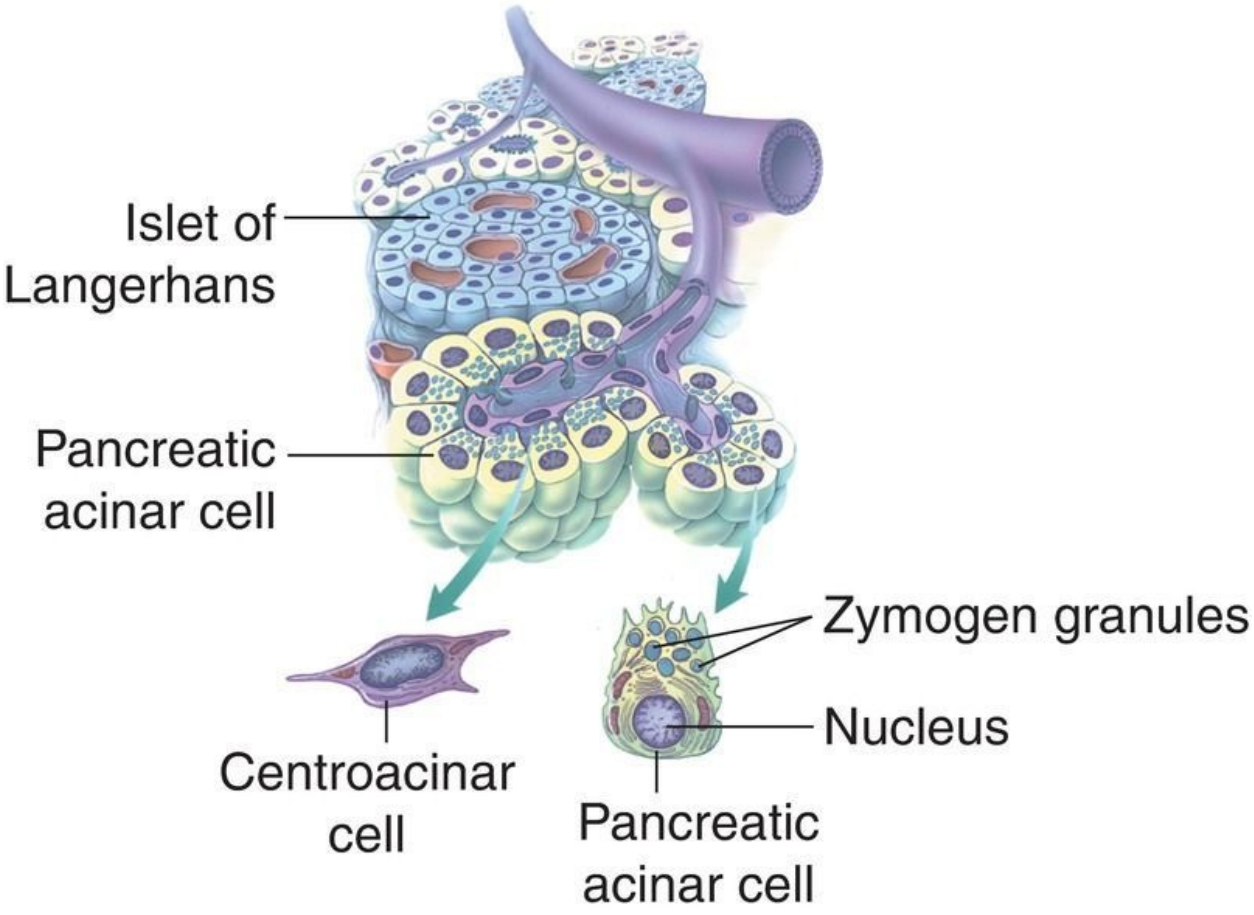

Pancreatic cells

KEY					
Ac	acinus	**CT**	connective tissue septa	**RBC**	erythrocyte
BV	blood vessel	**IL**	islets of Langerhans	**ZG**	zymogen granule
CA	centroacinar cell	**N**	nucleus		

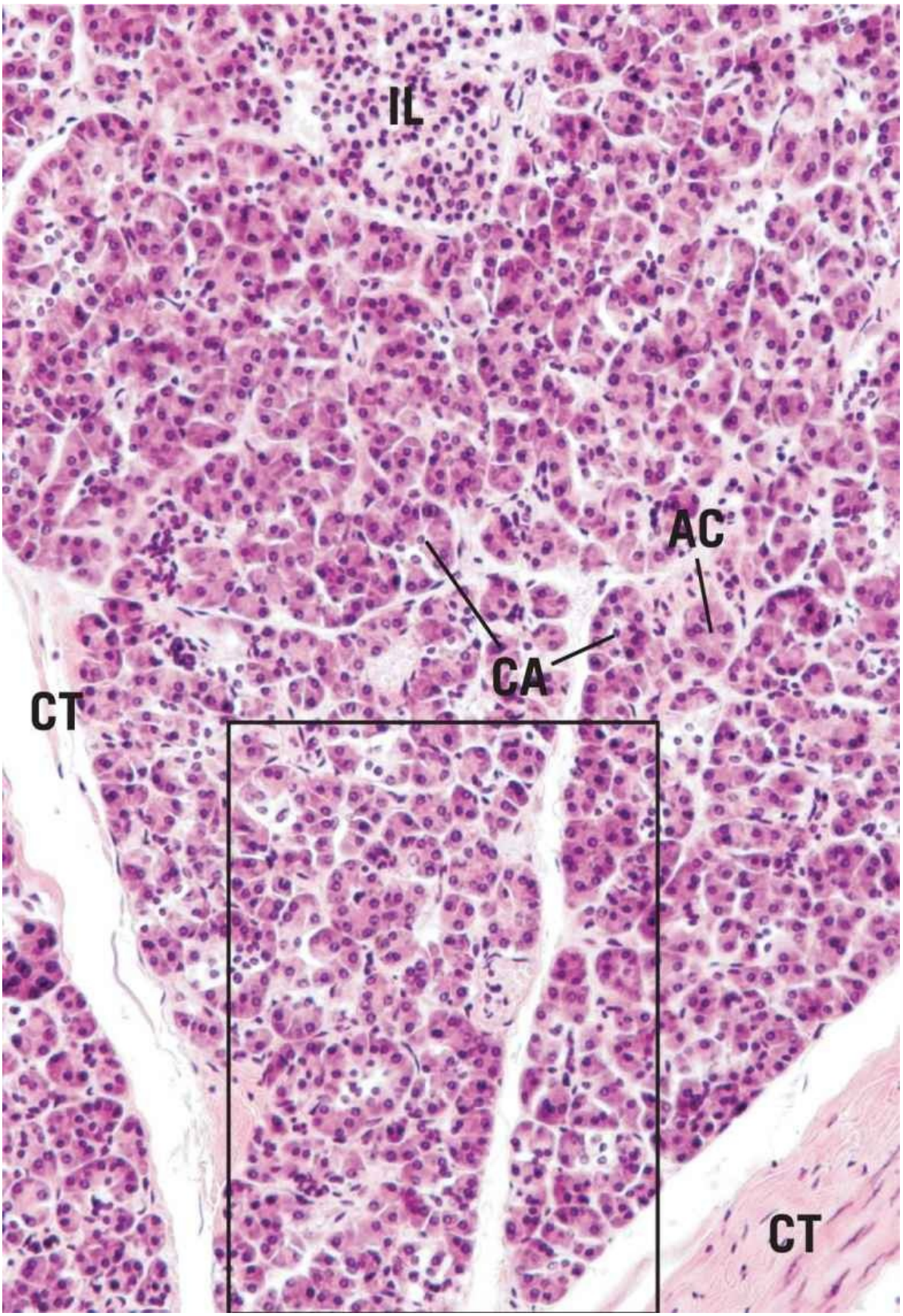
IL
AC
CA
CT
CT

FIGURE 1

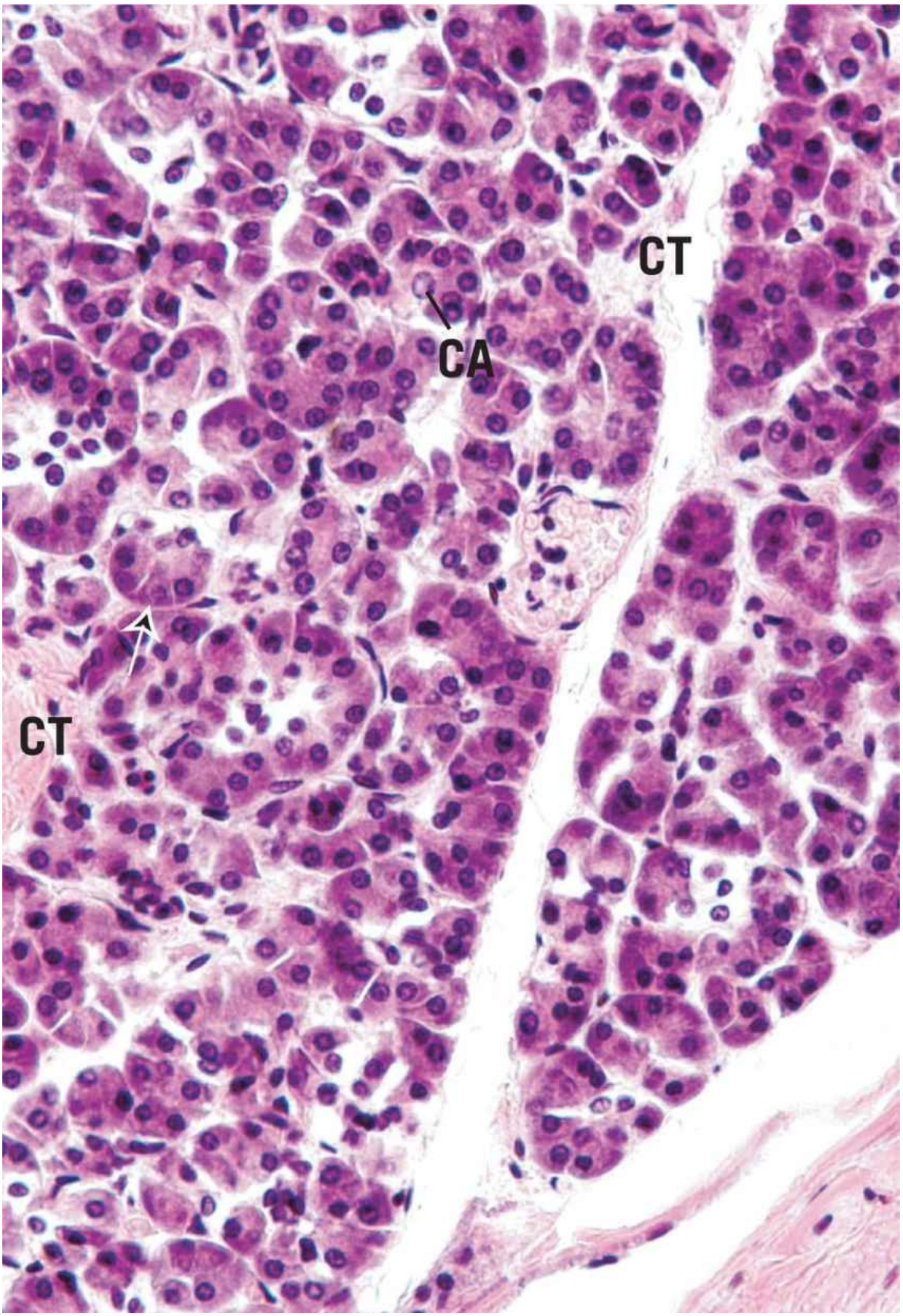
CT
CA
CT

FIGURE 2

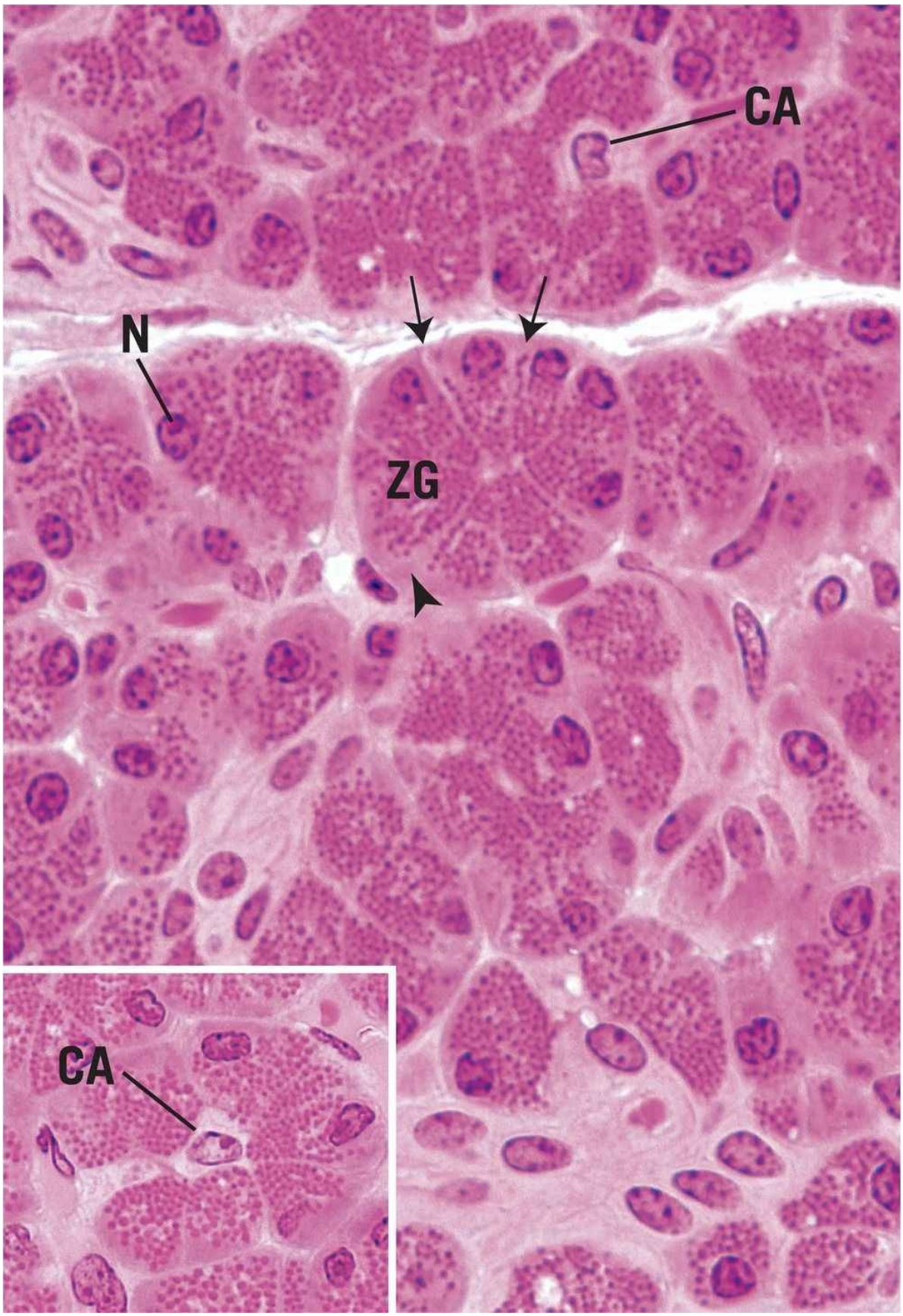
CA
N
ZG
CA

FIGURE 3

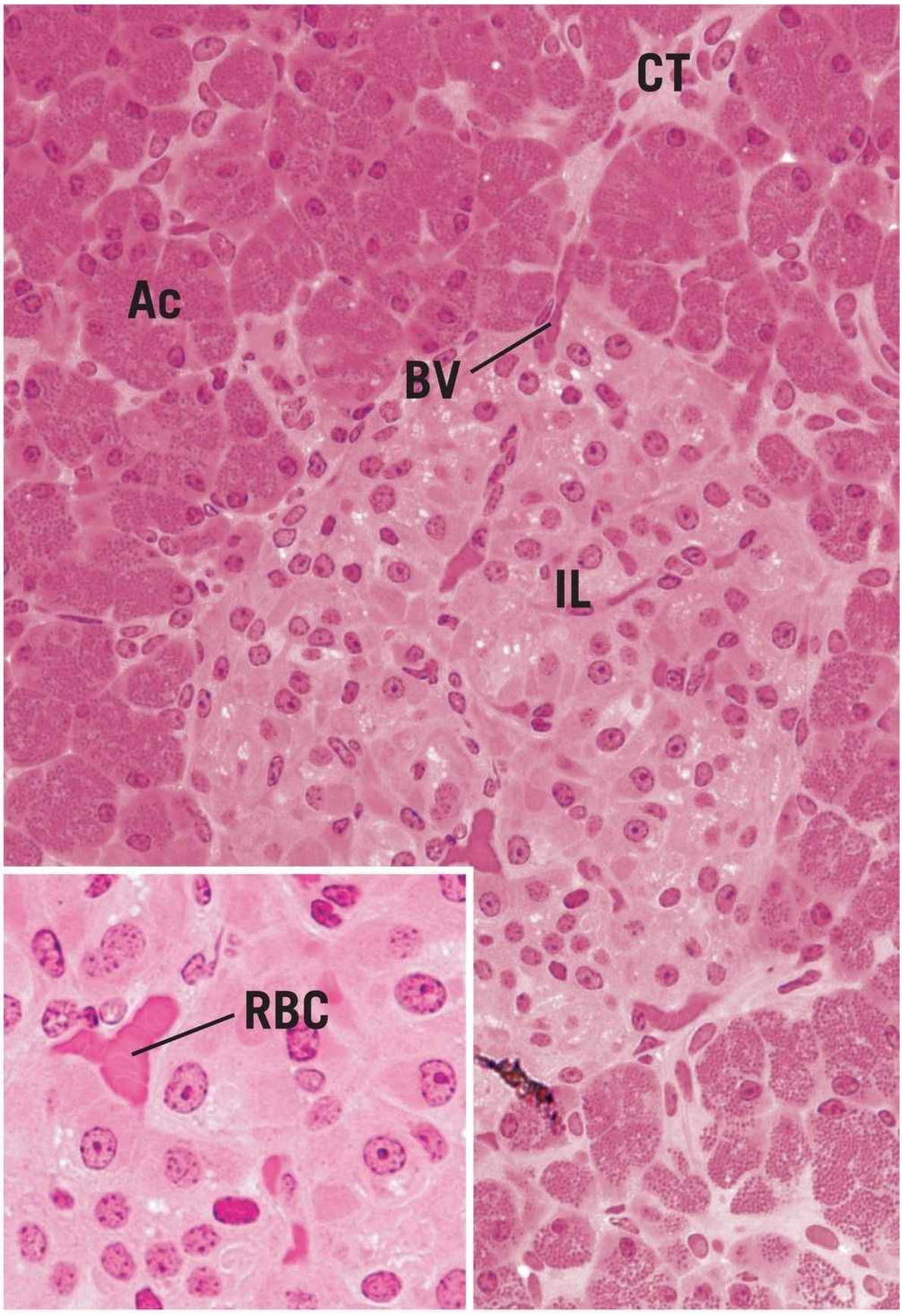
CT
Ac
BV
IL
RBC

FIGURE 4

PLATE 15-3 Liver

FIGURE 1 Liver. Pig. Paraffin section. ×14.

Note that the liver is invested by a connective tissue capsule, **Glisson's capsule** (GC), from which, in the pig, **septa** (S) extend to subdivide the gland into more or less hexagon-shaped classical **lobules** (Lo). Blood vessels, lymph vessels, and bile ducts travel within the connective tissue septa to reach the apices of the classic lobules, which are known as the **portal areas** (PA). Bile reaches the portal areas from within the lobules, whereas blood enters the substance of the lobules from the portal areas. Within each lobule, the blood flows through tortuous channels, the liver sinusoids, to enter the **central vein** (CV) in the middle of the classical lobule.

FIGURE 2 Liver. Dog. Paraffin section. ×132.

The portal area of the liver houses terminal branches of the **hepatic artery** (HA) and **portal vein** (PV). Note that the vein is much larger than the artery and its wall is very thin in comparison to the size of its lumen. Branches of **lymph vessels** (LV) and **bile ducts** (BD) are also present in the portal area. Bile ducts may be recognized by their cuboidal-to-columnar epithelium. Observe that unlike in the pig, connective tissue septa do not demarcate the boundaries of classic liver lobules, although the various structures of the portal area are invested by connective tissue elements. **Plates of liver cells** (PL) and **sinusoids** (Si) extend from the portal areas.

FIGURE 3 Liver. Monkey. Plastic section. ×132.

The **central vein** (CV) of the liver lobule (a terminal radix of the hepatic vein) collects blood from the **sinusoids** (Si) and delivers it to sublobular veins. The **plates of liver cells** (PL) and hepatic sinusoids appear to radiate, as spokes of a

wheel, from the central vein. The *boxed area* is presented at a higher magnification in Figure 4.

FIGURE 4 Liver. Monkey. Plastic section. ×270.

This photomicrograph is a higher magnification of the *boxed area* of the previous figure. Note that the lumen of the **central vein** (CV) is lined by a simple squamous **epithelium** (Ep), which is continuous with the endothelial lining of the hepatic **sinusoids** (Si), tortuous vascular channels that freely communicate with each other. Observe also that the **liver plates** (LP) are composed of **hepatocytes** (H), one to two cell layers thick, and that each plate is bordered by sinusoids.

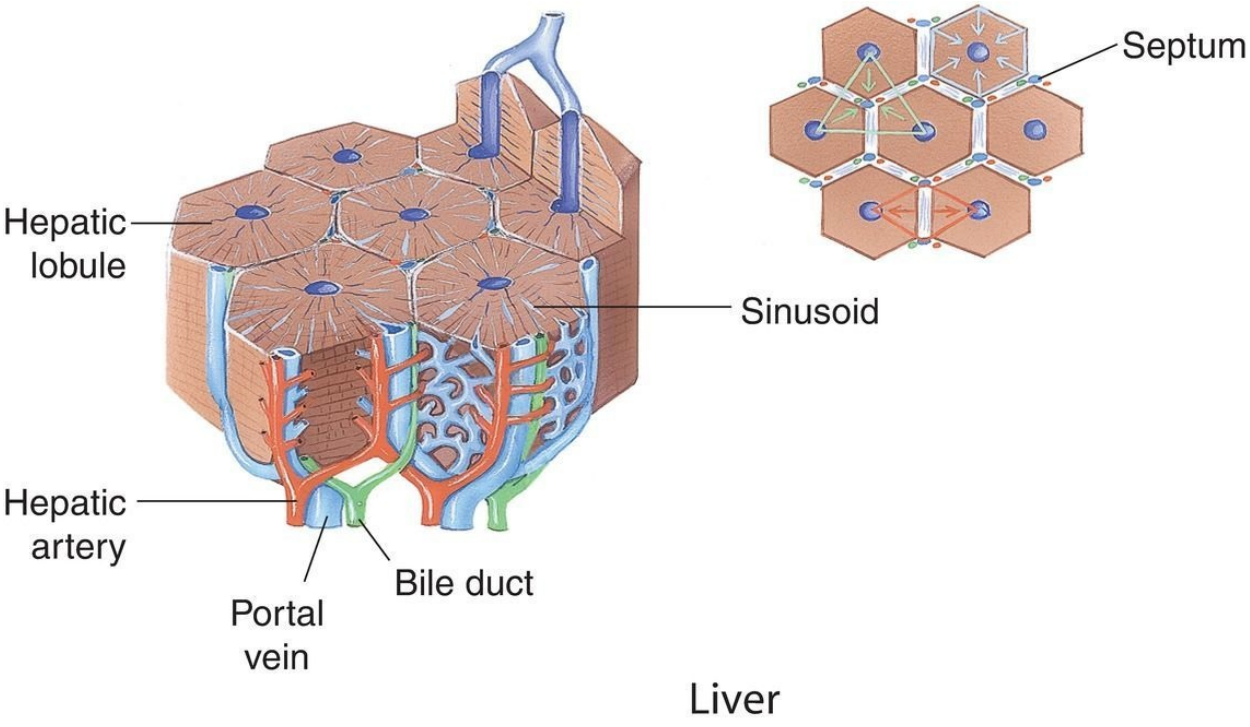

KEY					
BD	bile duct	**HA**	hepatic artery	**PL**	plates of liver cells
CV	central vein	**Lo**	lobule	**PV**	portal vein
Ep	epithelium	**LP**	liver plates	**S**	septa
GC	Glisson's capsule	**LV**	lymph vessel	**Si**	sinusoid
H	hepatocyte	**PA**	portal area		

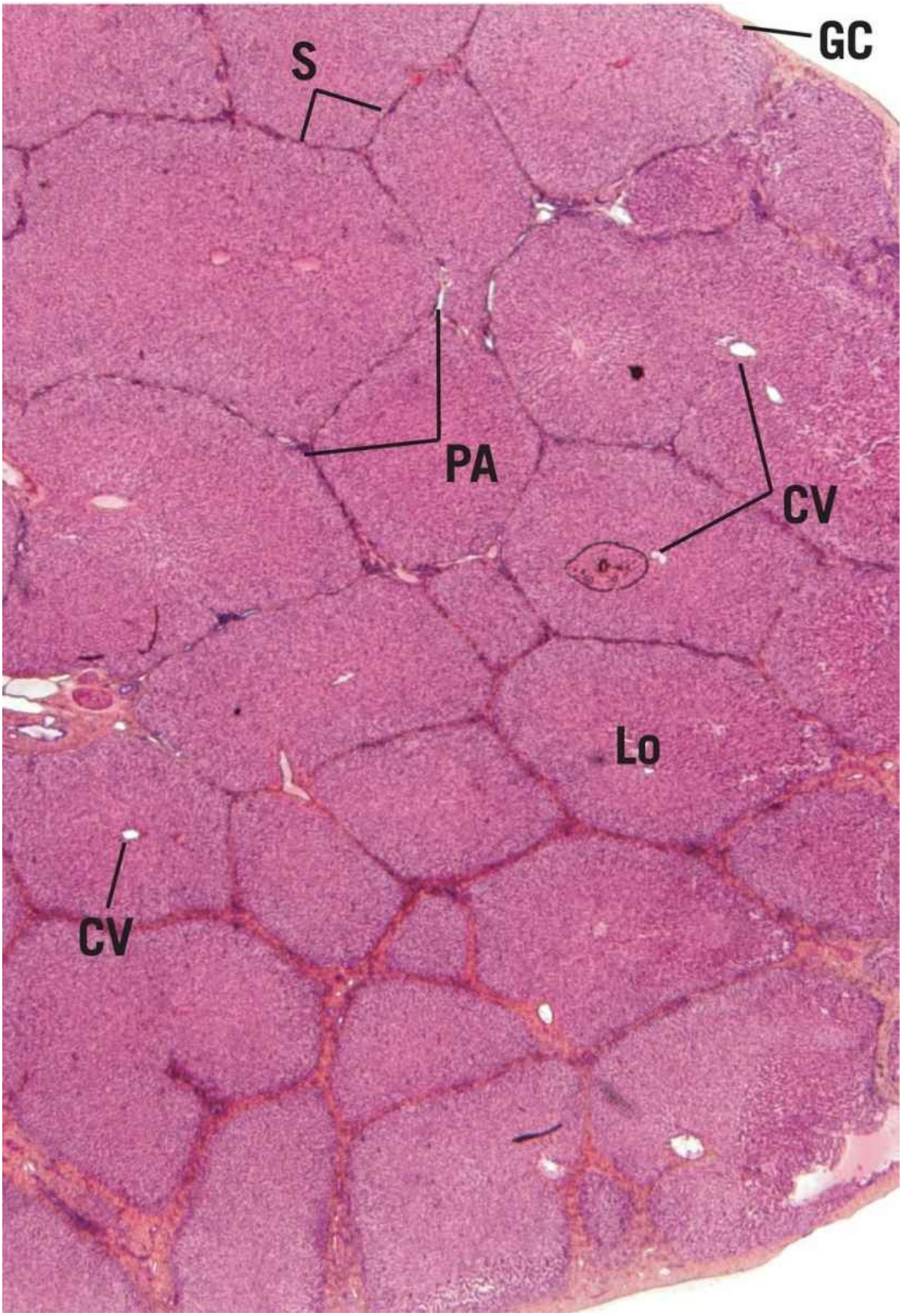
GC
S
PA
CV
Lo
CV

FIGURE 1

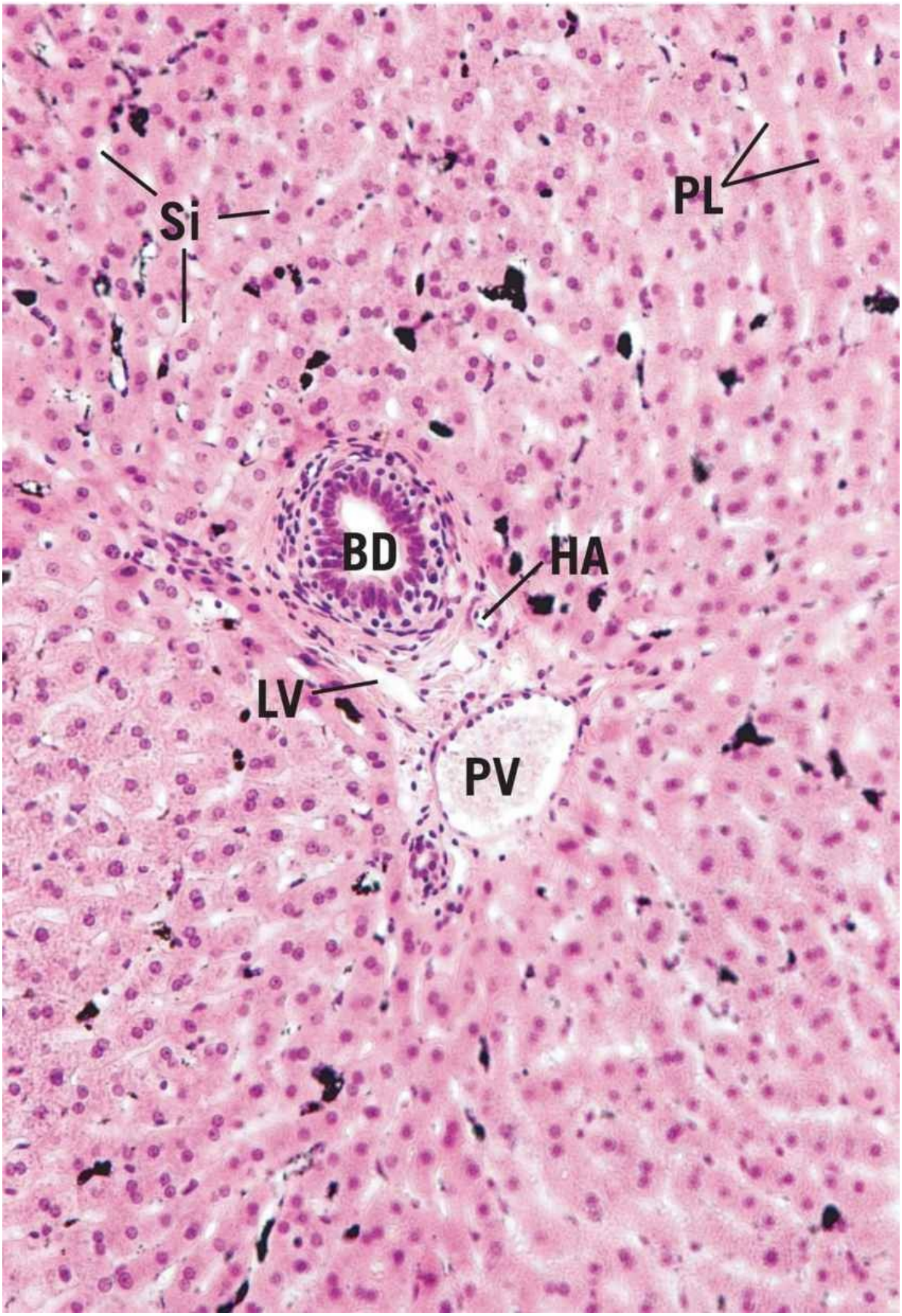
Si
PL
BD
HA
LV
PV

FIGURE 2

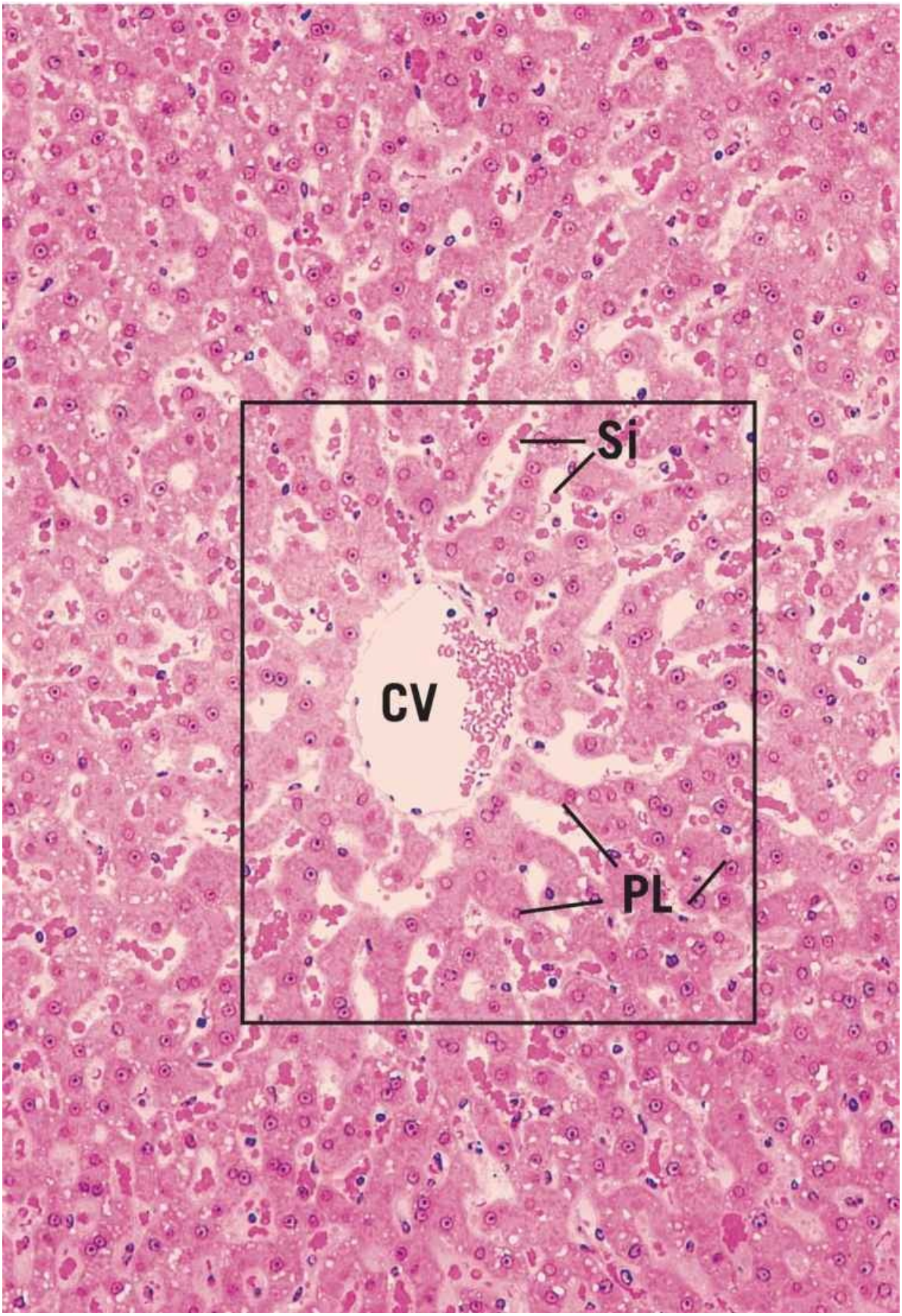
Si
CV
PL

FIGURE 3

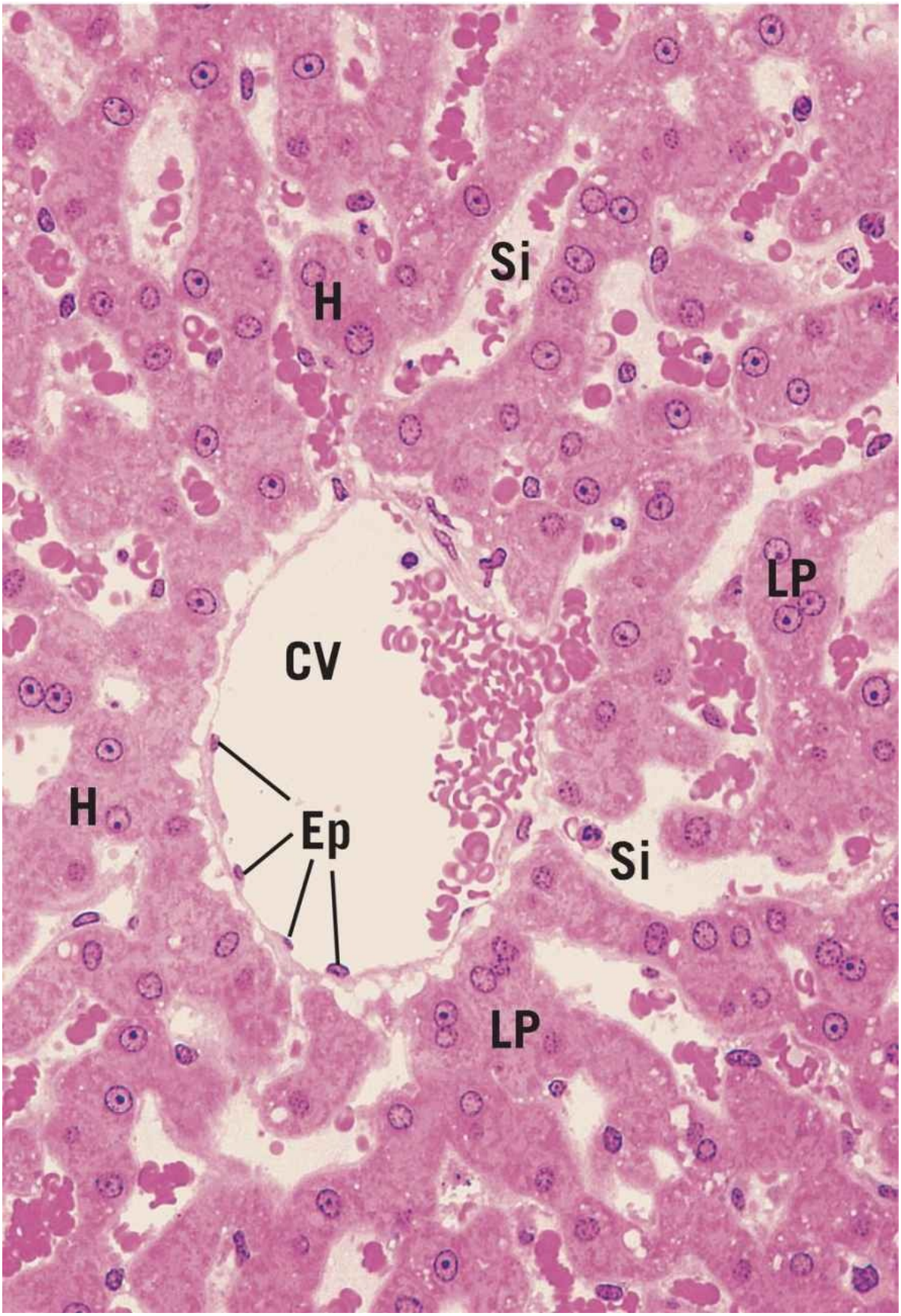
H
Si
CV
LP
H
Ep
Si
LP

FIGURE 4

PLATE 15-4 Liver, Gallbladder

FIGURE 1 Liver. Monkey. Plastic section. ×540.

This photomicrograph is a high magnification of **liver plates** (LP). Observe that individual **hepatocytes** (H) are polygonal in shape. Each hepatocyte possesses one or two nuclei, although occasionally some have three nuclei. Plates of hepatocytes enclose hepatic **sinusoids** (Si) that are lined by **sinusoidal lining cells** (SC); therefore, hepatocytes do not come into direct contact with the bloodstream. The space between the sinusoidal lining cells and the hepatocytes, the space of Disse, is at the limit of resolution of the light microscope. *Inset*. **Liver. Human. Paraffin section.** ×540. The hepatocyte cell membranes are clearly evident in this photomicrograph. Note that in fortuitous sections, small intercellular spaces (*arrows*) are recognizable. These are bile canaliculi through which bile flows to the periphery of the lobule.

FIGURE 2 Liver. Paraffin section. ×540.

A system of macrophages known as **Kupffer cells** (KC) is found interspersed among the endothelial lining cells of liver **sinusoids** (Si). These macrophages are larger than the epithelial cells and may be recognized by the presence of phagocytosed material within them. Kupffer cells may be demonstrated by injecting an animal intravenously with India ink, as is the case in this specimen. Observe that some cells appear as large, black smudges since they are filled with phagocytosed ink (*asterisk*), whereas other cells possess only small quantities of the phagocytosed material (*arrowheads*). Note also that much of the sinusoidal lining is devoid of ink, indicating that the endothelial cells are probably not phagocytic.

FIGURE 3 Gallbladder. Human. Paraffin section. ×132.

The gallbladder is a pear-shaped, hollow organ that functions in storing and concentrating bile. Its histologic structure is relatively simple, but its appearance may be deceiving. The mucosa of an empty gallbladder, as in this photomicrograph, is thrown into numerous folds (*arrows*), providing it with a glandular morphology. However, close observation of the **epithelium** (Ep) demonstrates that all of the simple columnar cells of the mucous membrane are identical. A loose **connective tissue** (CT), sometimes referred to as a lamina propria, lies deep to the epithelium. Observe that a muscularis mucosae is lacking, and the **smooth muscle** (SM) surrounding the connective tissue is the muscularis externa. The outermost coat of the gallbladder is a serosa or adventitia. A region similar to the *boxed area* is presented in Figure 4.

FIGURE 4 Gallbladder. Human. Paraffin section. ×540.

This photomicrograph is a higher magnification of a region similar to the *boxed area* of Figure 3. Note that the **epithelium** (Ep) is composed of identical-appearing tall columnar cells, whose **nuclei** (N) are basally oriented. The lateral cell membranes are evident in certain regions (*arrows*), whereas the apical brush border is usually not visible in hematoxylin and eosin–stained specimens. Observe that a relatively thick **basement membrane** (BM) separates the epithelium from the underlying loose **connective tissue** (CT).

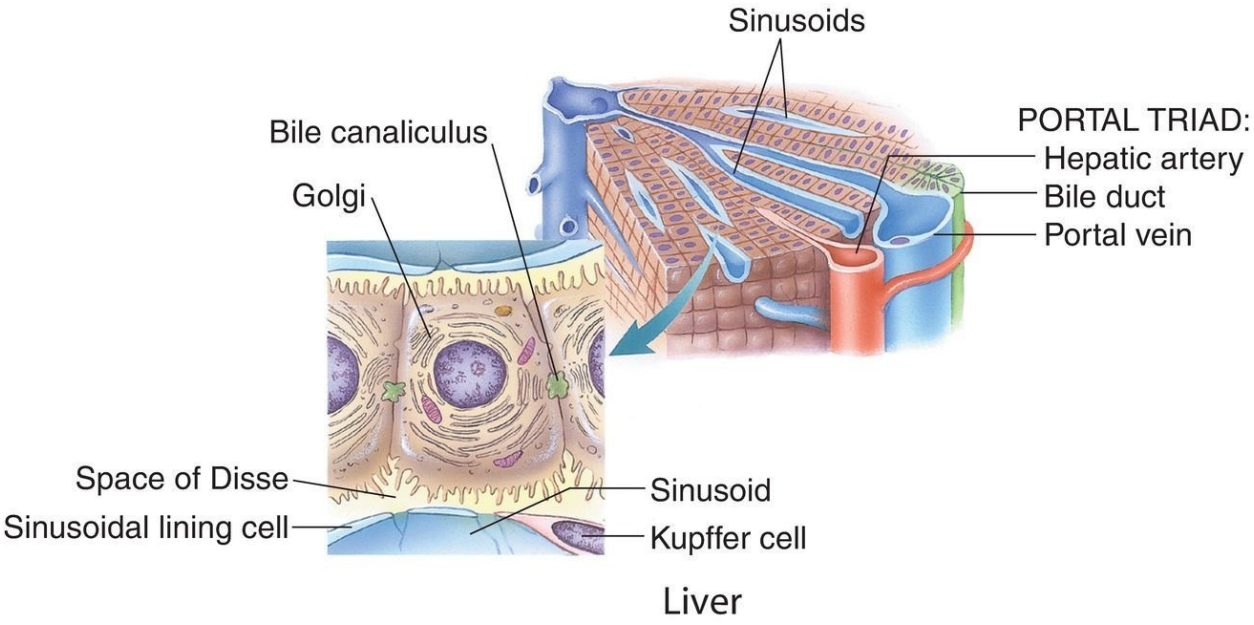

KEY

BM	basement membrane	**KC**	Kupffer cell	**Si**	sinusoid
CT	connective tissue	**LP**	liver plate	**SM**	smooth muscle
Ep	epithelium	**N**	nucleus		
H	hepatocyte	**SC**	sinusoidal lining cell		

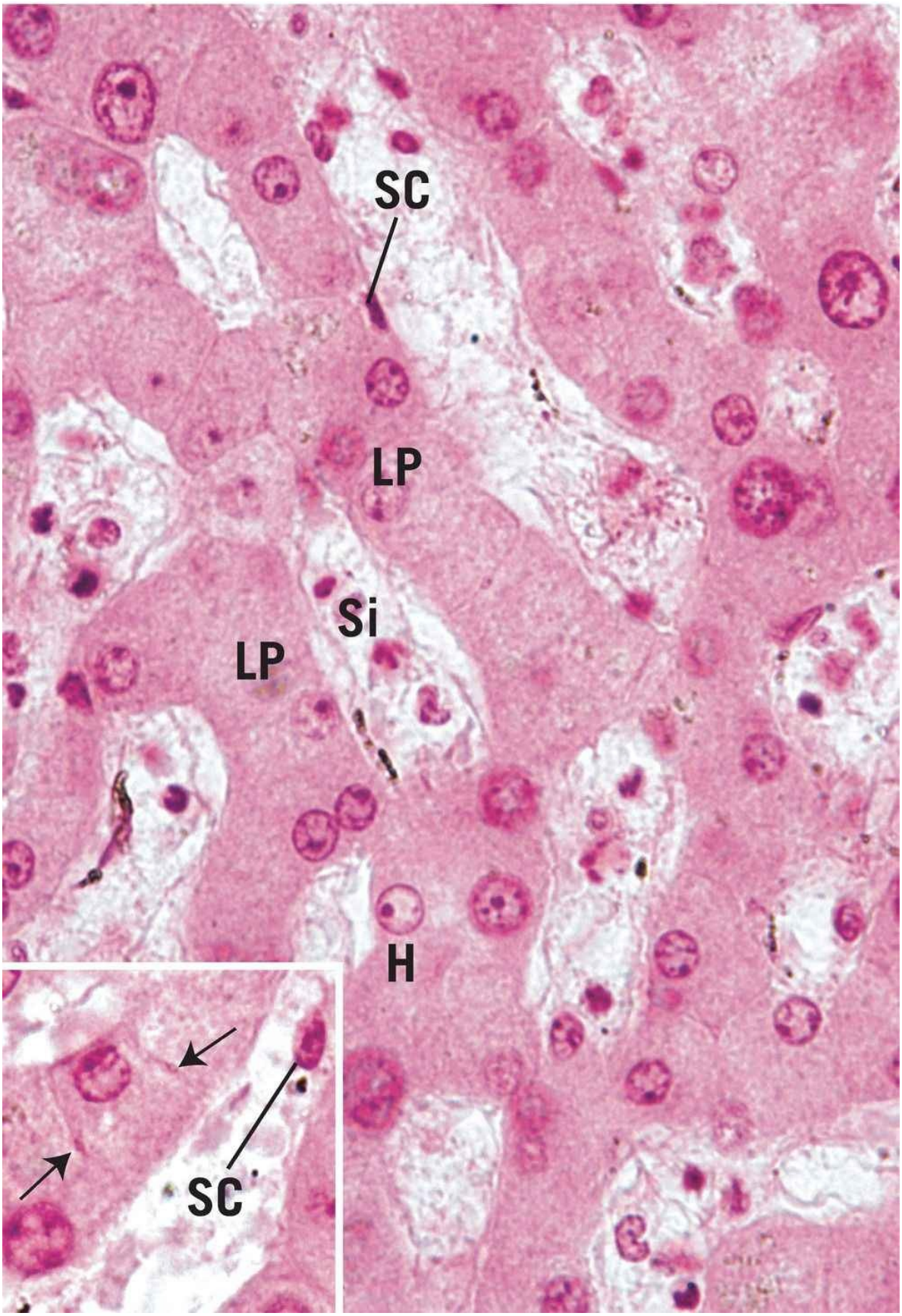
SC
LP
Si
LP
H
SC

FIGURE 1

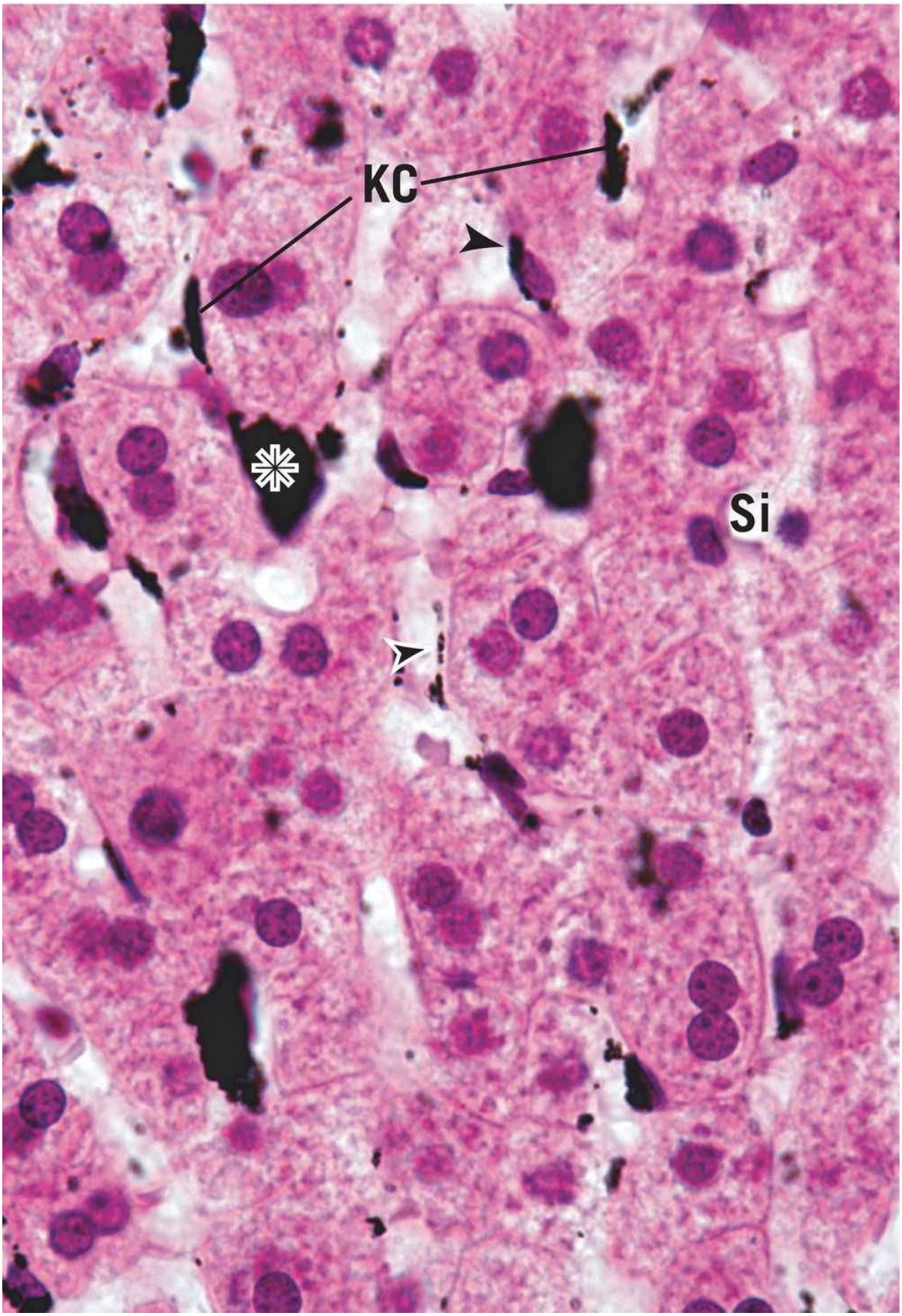
KC
Si

FIGURE 2

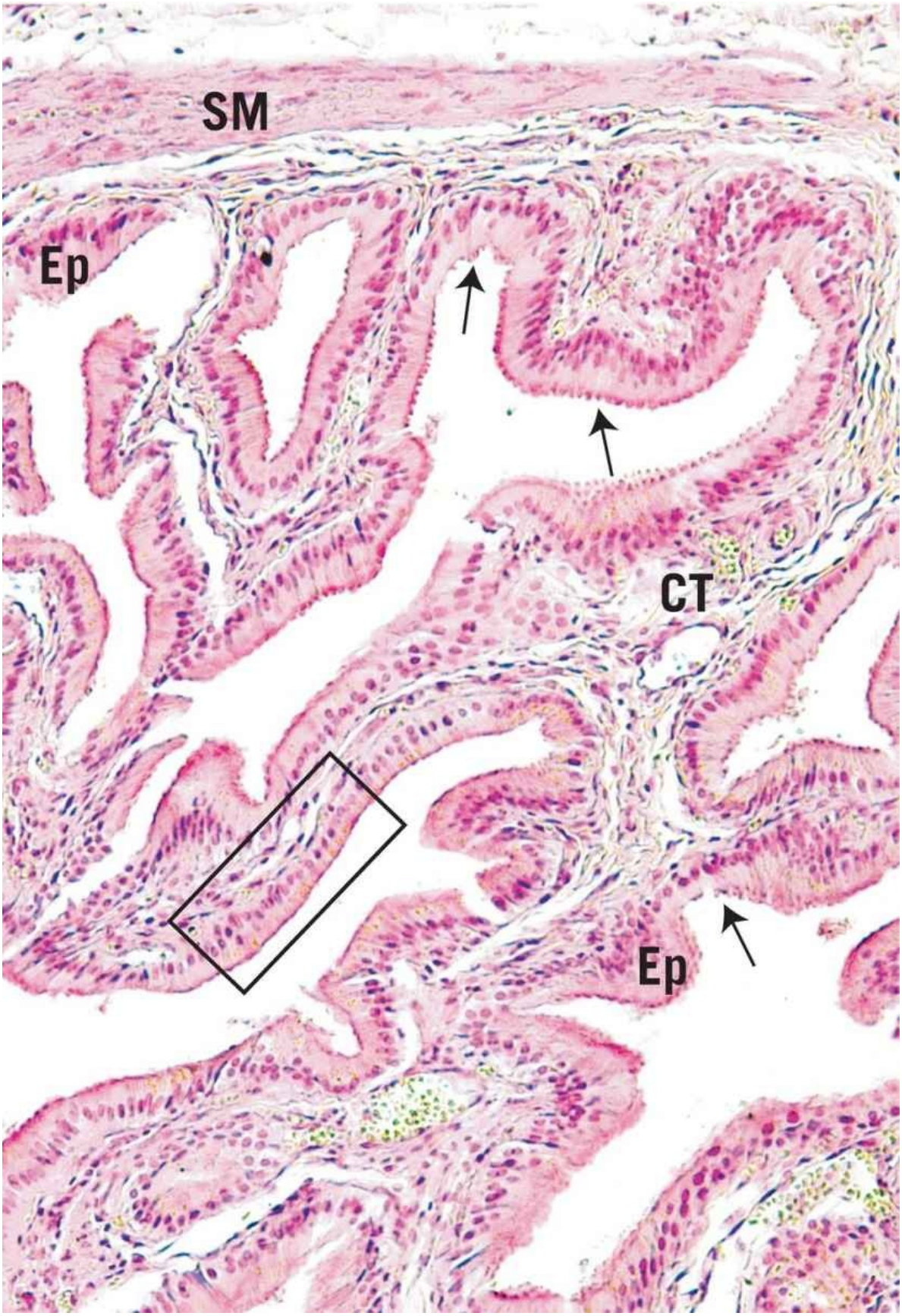
SM
Ep
CT
Ep

FIGURE 3

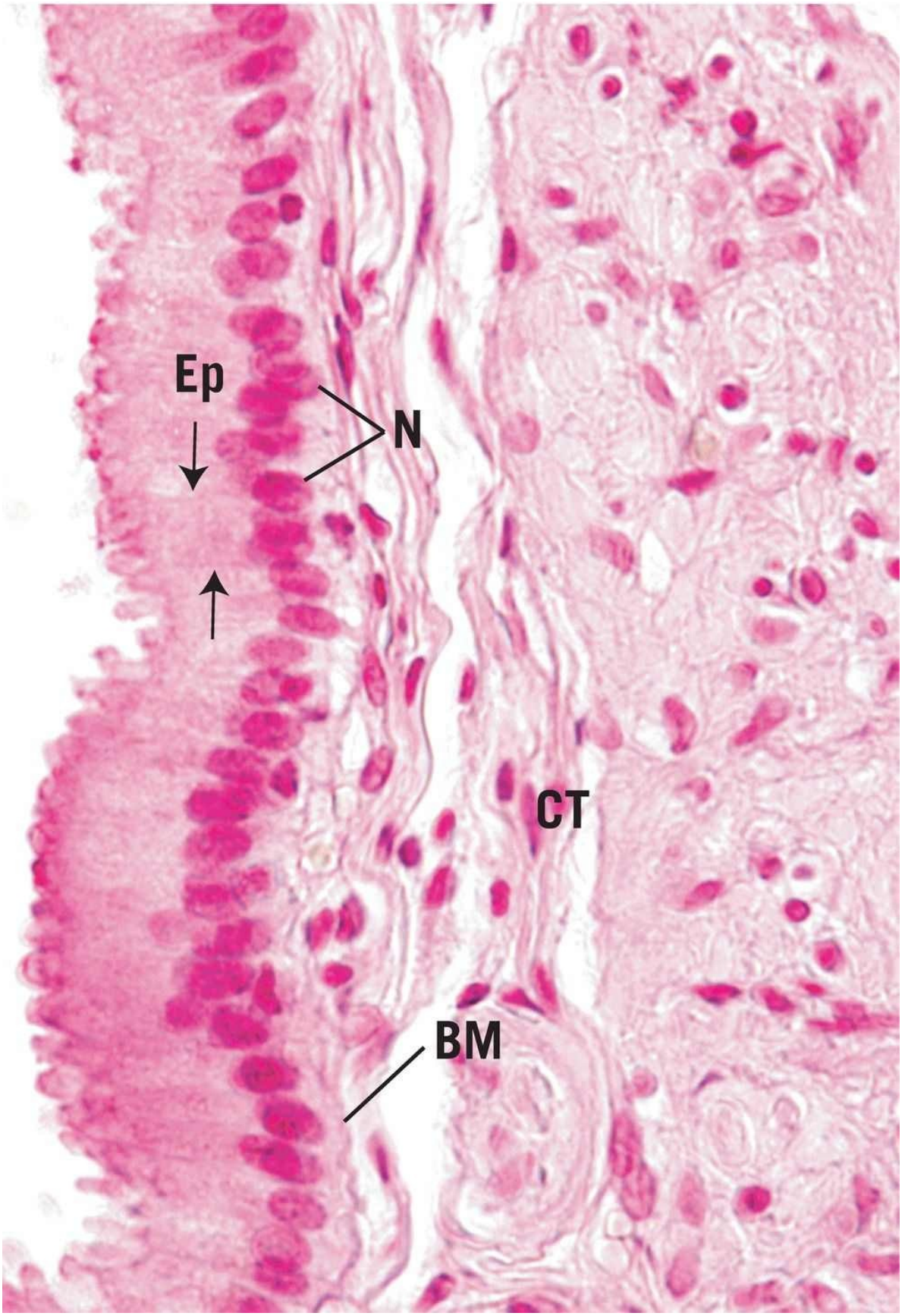
Ep
N
CT
BM

FIGURE 4

PLATE 15-5 Salivary Gland, Electron Microscopy

FIGURE 1 Sublingual gland. Human. Electron microscopy. ×4,050.

The human sublingual gland is composed mostly of mucous acini capped by serous demilunes. The **mucous cells** (mc) display numerous **filamentous bodies** (f) and secretory granules, which appear to be empty (*asterisks*). The **serous cells** (dc) may be recognized by their paler cytoplasm and the presence of secretory granules (*arrows*) housing electron-dense materials. Note also the presence of **myoepithelial cells** (myo), whose processes (*arrowheads*) encircle the acinus. (Courtesy of Dr. A. Riva.)

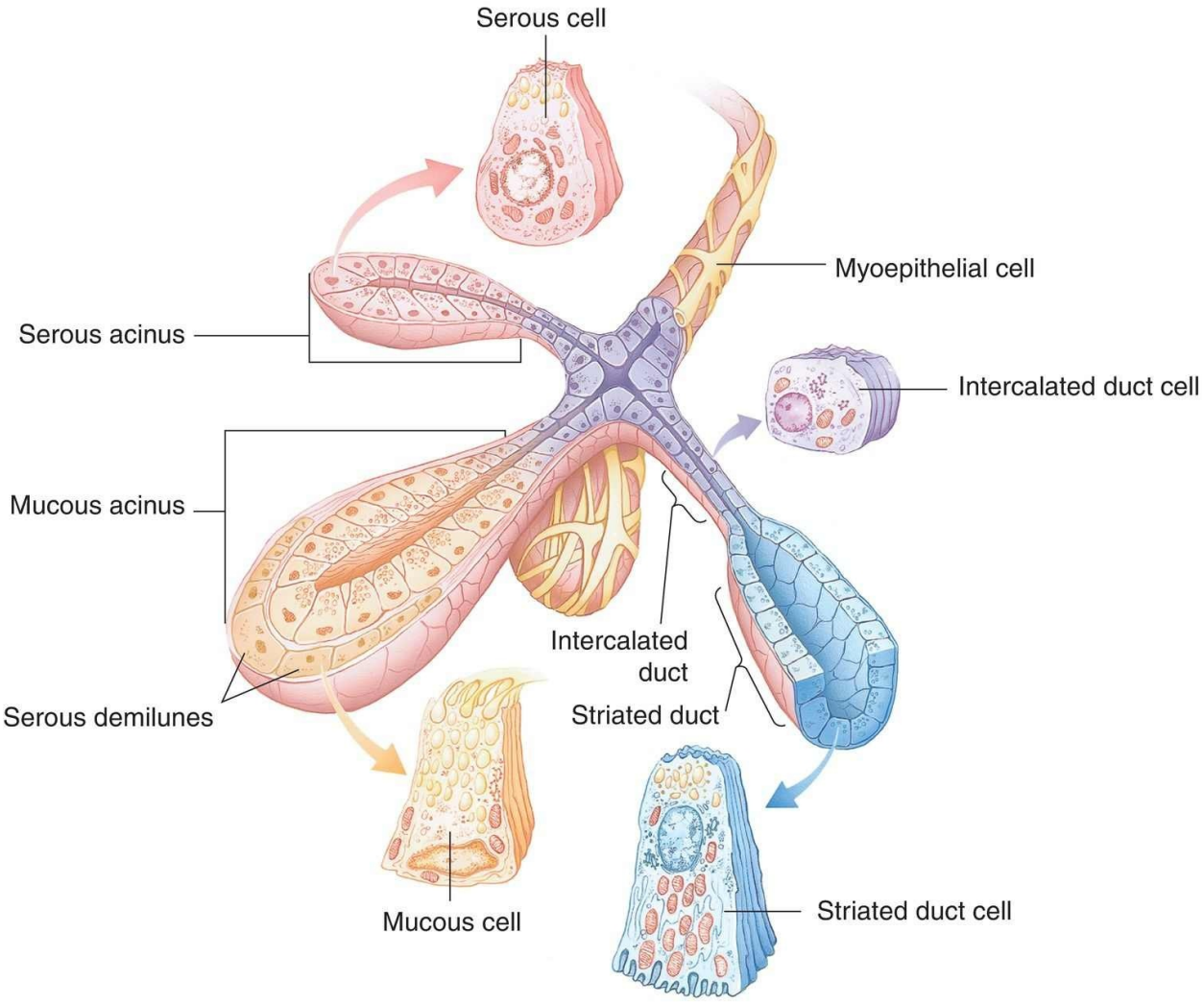

Salivary glands

KEY

dc	serous cells	**mc**	mucous cells
f	filamentous bodies	**myo**	myoepithelial cells

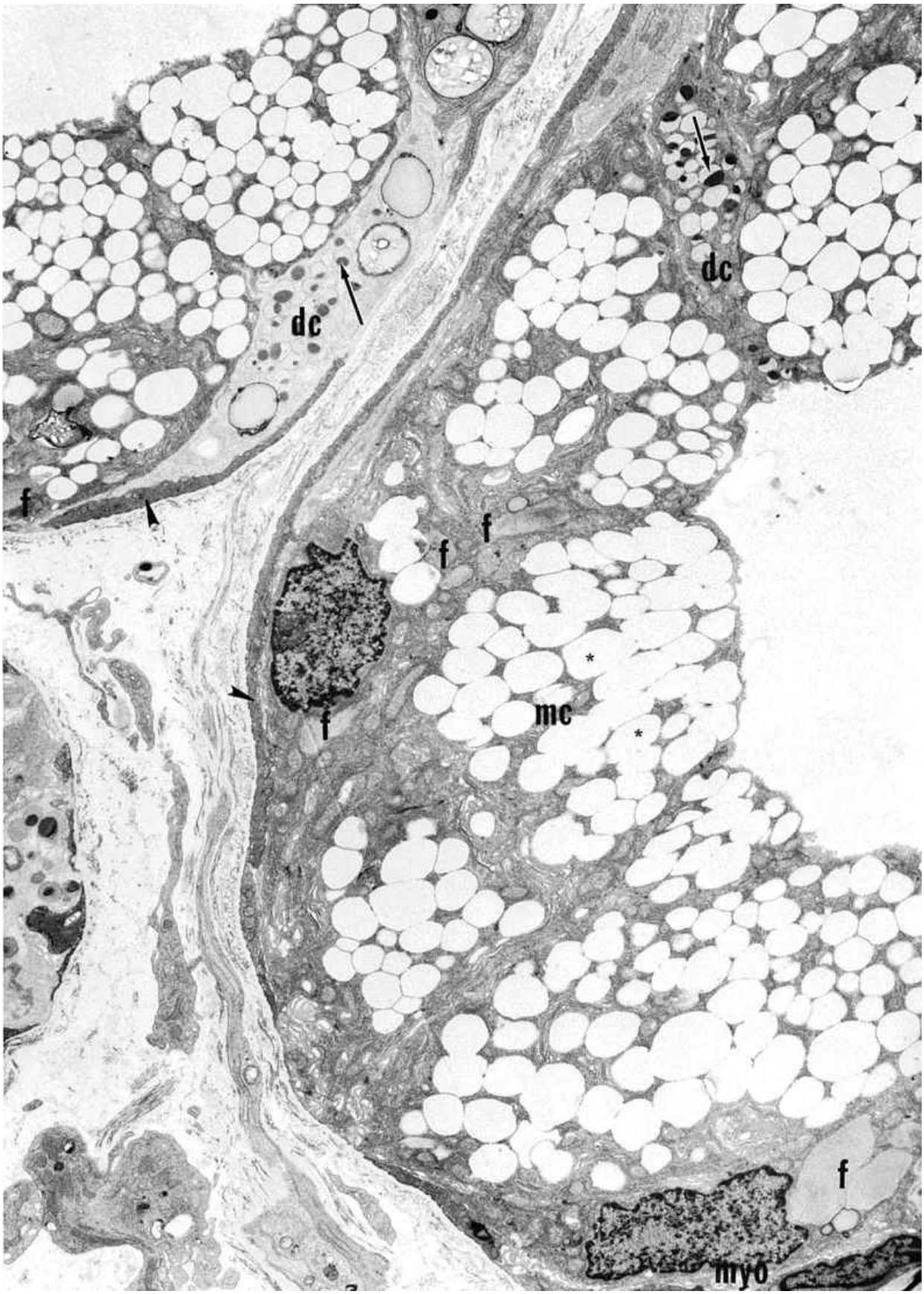
dc
dc
f
f
f
f
mc
f
nryo

FIGURE 1

PLATE 15-6 Liver, Electron Microscopy

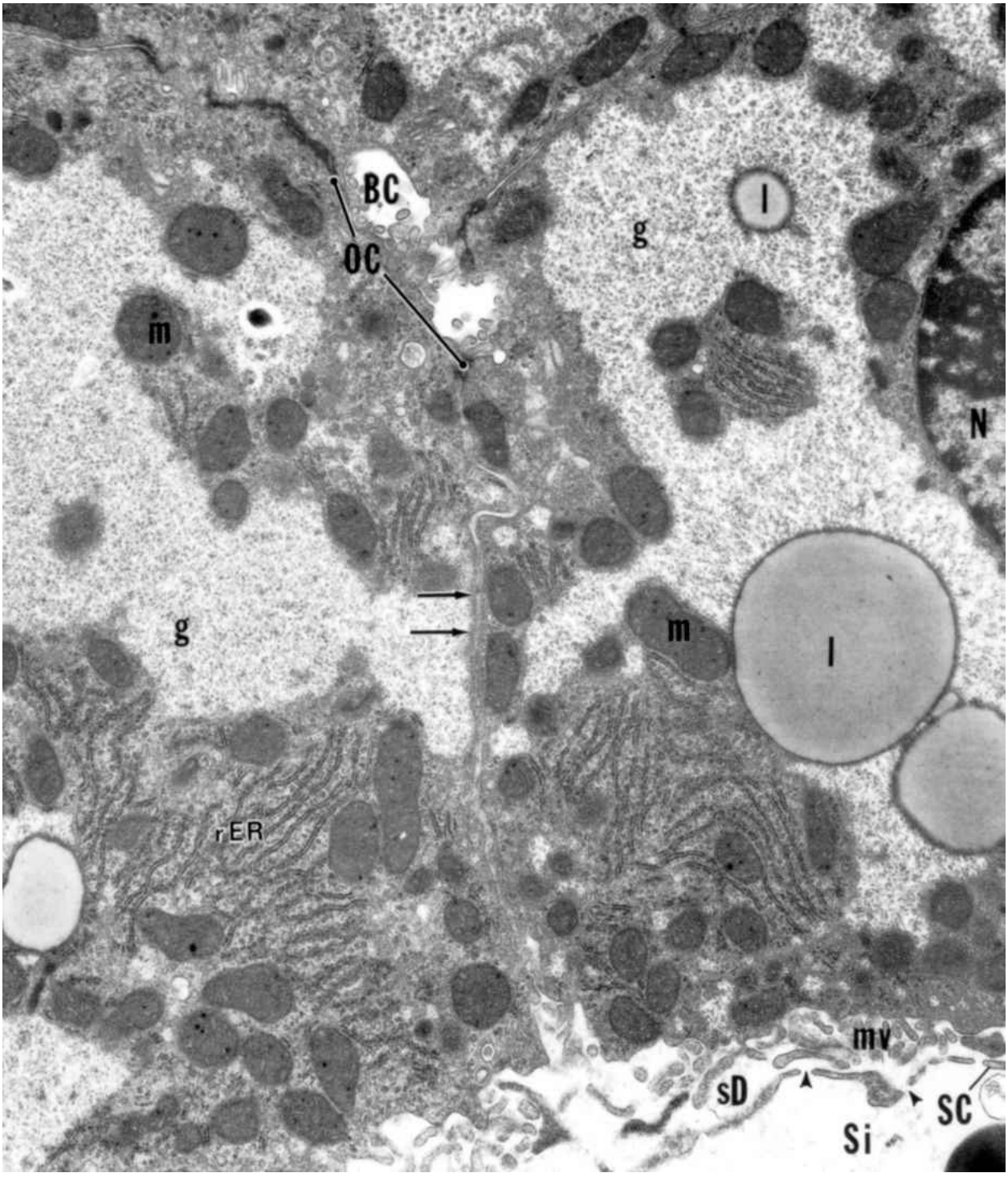

FIGURE 1

FIGURE 1 Liver. Mouse. Electron microscopy. ×11,255.

The hepatocytes of this electron micrograph display two of their surfaces, one bordering a **sinusoid** (Si) and the other where two parenchymal cells contact each other (*arrows*). The sinusoidal surface displays **microvilli** (mv) that extend into the **space of Disse** (sD). They almost contact **sinusoidal lining cells** (SC) that present numerous fenestrae (*arrowheads*). The parenchymal contacts are characterized by the presence of **bile canaliculi** (BC), intercellular spaces that are isolated by the formation of **occluding junctions** (OC). The cytoplasm of hepatocytes houses the normal cellular complements, such as numerous **mitochondria** (m), elements of **rough endoplasmic reticulum** (rER), Golgi apparatus, smooth endoplasmic reticulum, lysosomes, and inclusions such as **glycogen** (g) and **lipid droplets** (l). The **nucleus** (N) of one of the hepatocytes is evident.

PLATE 15-7 Islet of Langerhans, Electron Microscopy

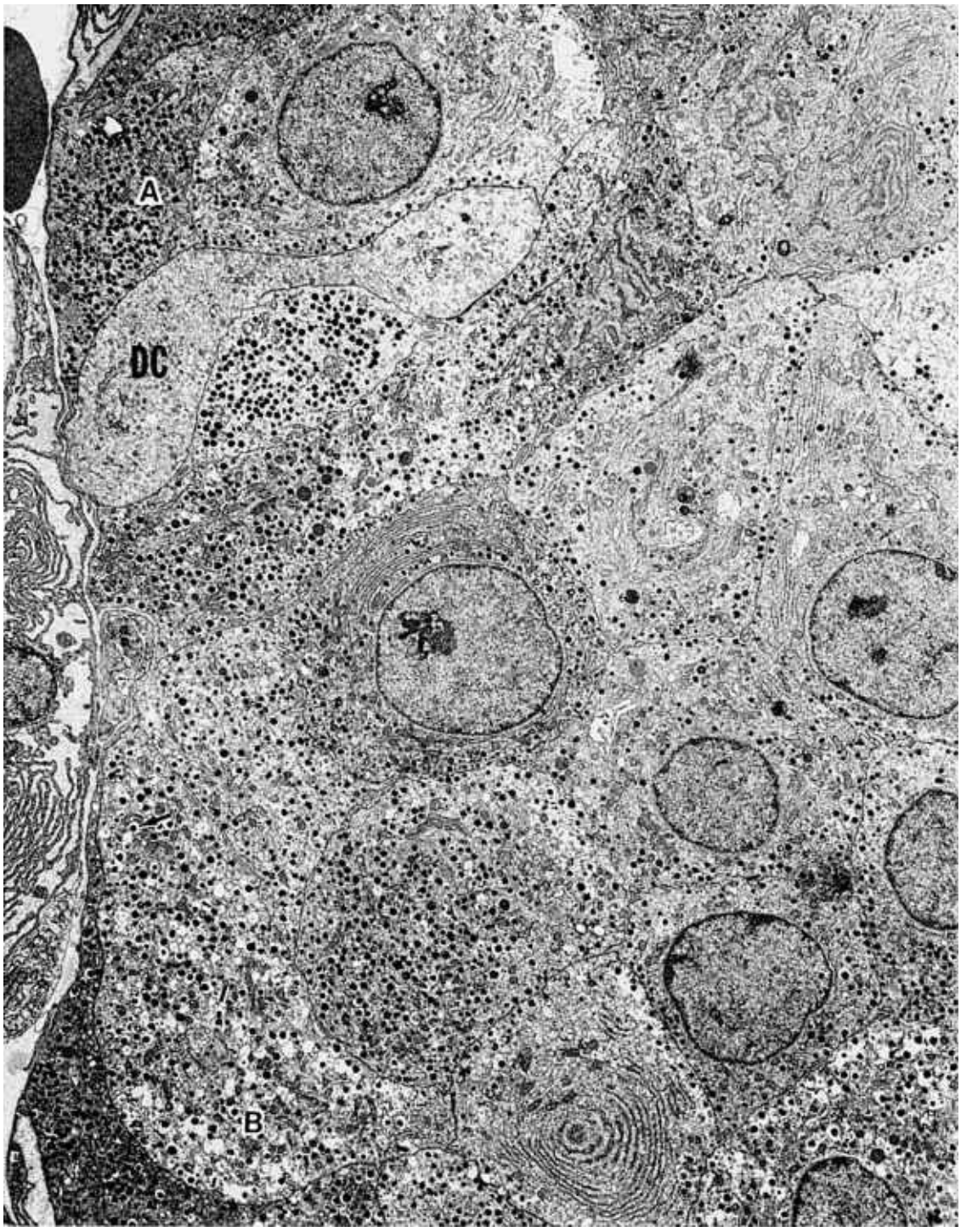

FIGURE 1

FIGURE 1 Islet of Langerhans. Rabbit. Electron microscopy. ×3,578.

The islets of Langerhans house four types of parenchymal cells, namely, A, B, C, and D cells. **B cells** (B) are the most numerous and may be recognized by the presence of secretory granules whose electron-dense core is surrounded by a clear zone. **A cells** (A), the second most numerous secretory cell, also house many secretory granules; however, these lack an electron-lucent periphery. **D cells** (DC) are the least numerous and are characterized by secretory granules that are much less electron dense than those of the other two cell types. (From Sato T, Herman L. Stereological analysis of normal rabbit pancreatic islets. Am J Anat 1981;161:71–84.)

Selected Review of Histologic Images

REVIEW PLATE 15-1

FIGURE 1 Sublingual gland. Human. Paraffin section. ×270.

The sublingual gland produces a mixed, but mostly mucous, saliva as is evidenced by the numerous **mucous acini** (MA), many with **serous demilunes** (*arrows*). The slender **connective tissue** (CT) elements of the sublingual gland subdivide the gland into lobes and lobules and also convey the **ducts** (D) and the vascular elements of the gland.

FIGURE 2 Parotid gland. Human. Paraffin section. ×270.

The parotid gland produces a serous saliva as is evidenced by the numerous **serous acini** (SA). The slender connective tissue elements of the parotid gland partition it into lobes and lobules and also is used by the **ducts** (D), vascular elements, and nerves that serve or just pass through the gland. As the individual ages, the gland displays the presence of **adipose cells** (AC).

FIGURE 3 Pancreas. Islet of Langerhans. Human. Paraffin section. ×132.

This photomicrograph displays both the exocrine and the endocrine portions of the human pancreas. The **islets of Langerhans** (IL) comprise the endocrine portion and they are isolated from the exocrine pancreas by reticular fibers, which invade the substance of each islet conveying blood vessels into and out of it. The **connective tissue** (CT) of the pancreas not only subdivides it into lobes and lobules but also conveys its vascular supply as well as the system of **ducts** (D) that deliver the exocrine secretions of the acinar cells of the **acini** (Ac) and of the centroacinar cells and intercalated ducts into the duodenum.

FIGURE 4 Pancreas. Human. Paraffin section. ×540.

This is a higher magnification of a region of Figure 1. Note that the **acinar cells** (AC) possess darker-staining cytoplasm and darker-staining nuclei than do the **centroacinar cells** (CA), which represent the beginning of the excretory duct system of the pancreas. The presence of the centroacinar cells clearly distinguishes the pancreas from the parotid gland whose acini do not possess centroacinar cells.

KEY

Ac	acini	**CT**	connective tissue	**MA**	mucous acini
AC	adipose cell	**D**	duct	**SA**	serous acini
CA	centroacinar cell	**IL**	islet of Langerhans		

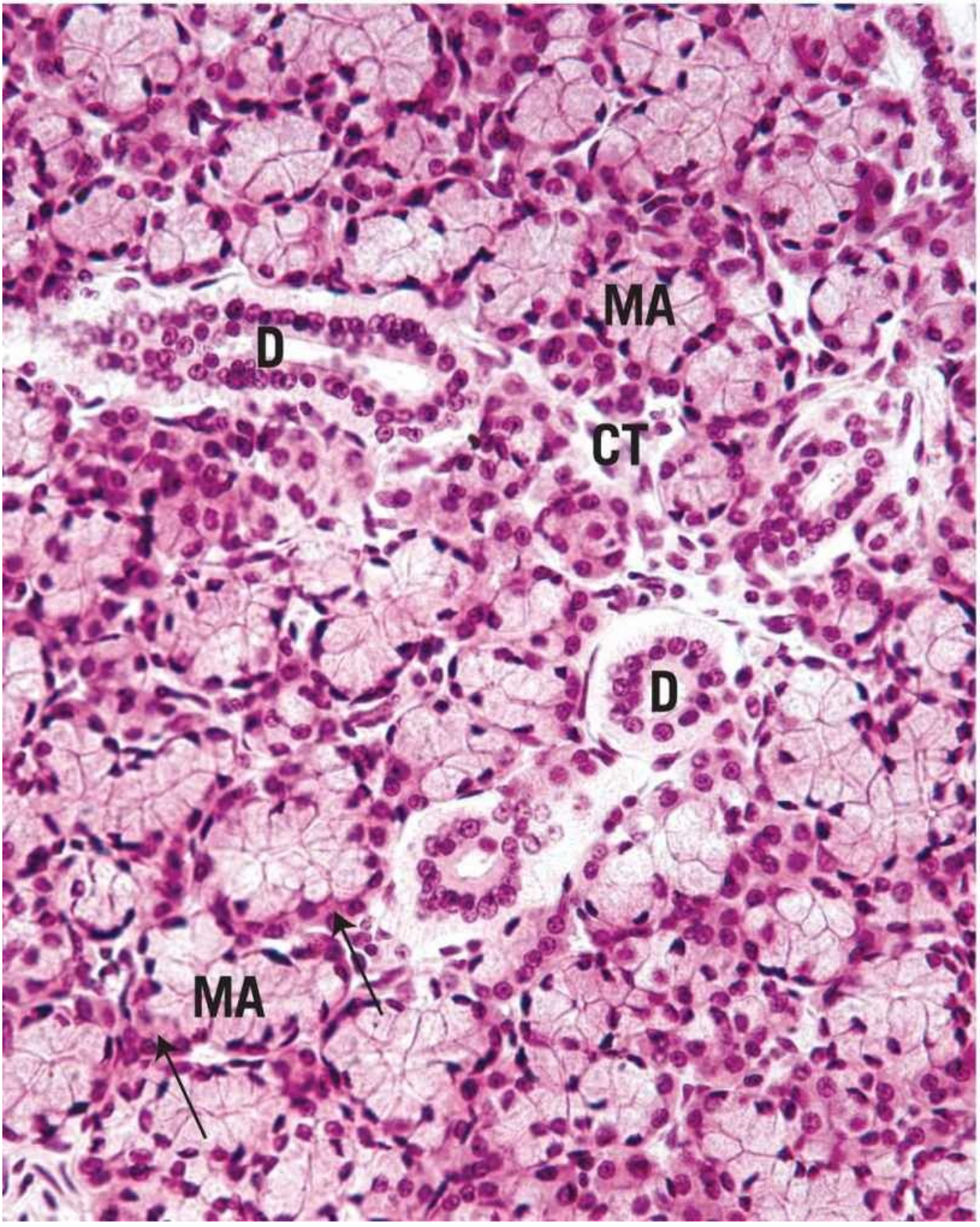

FIGURE 1

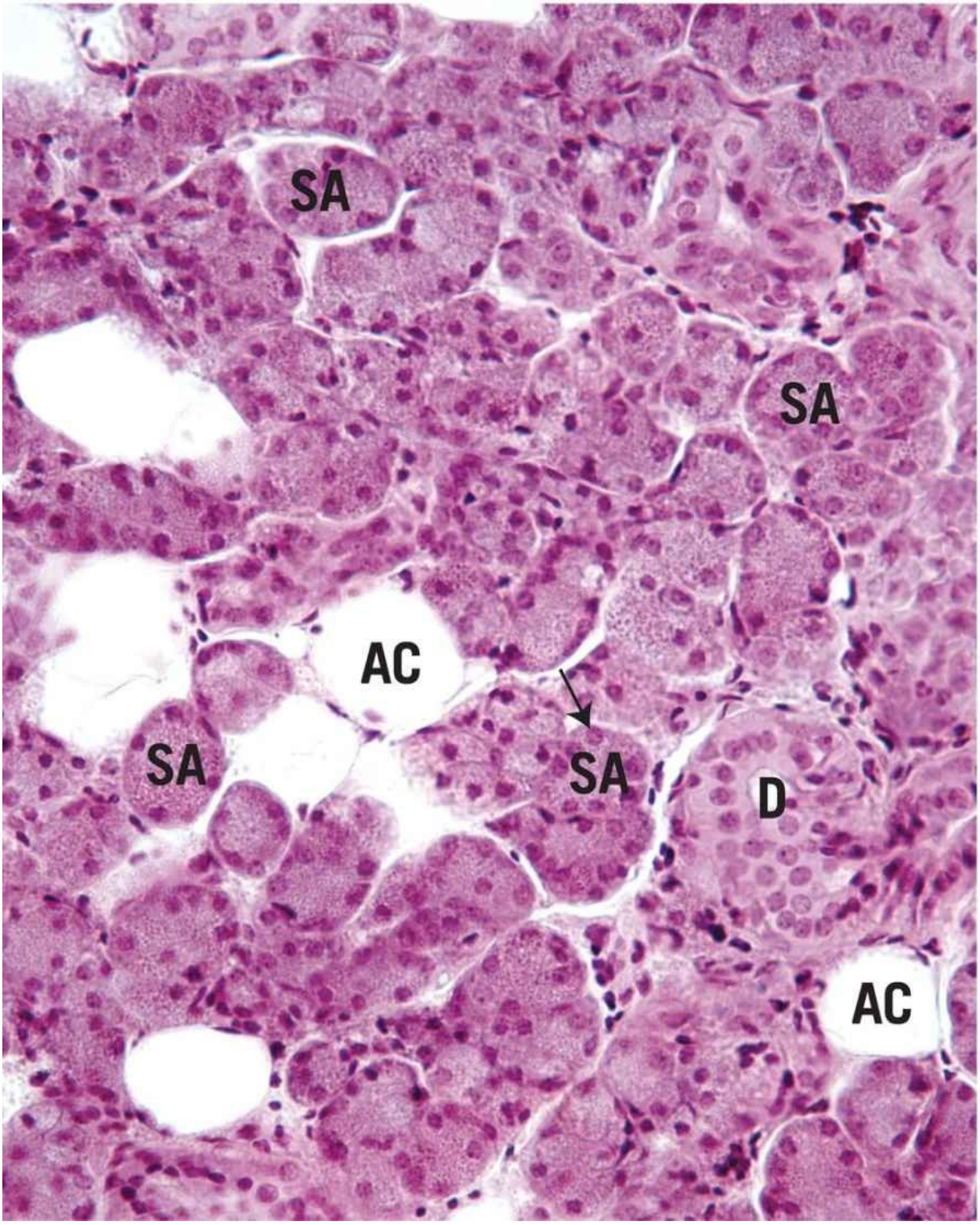

FIGURE 2

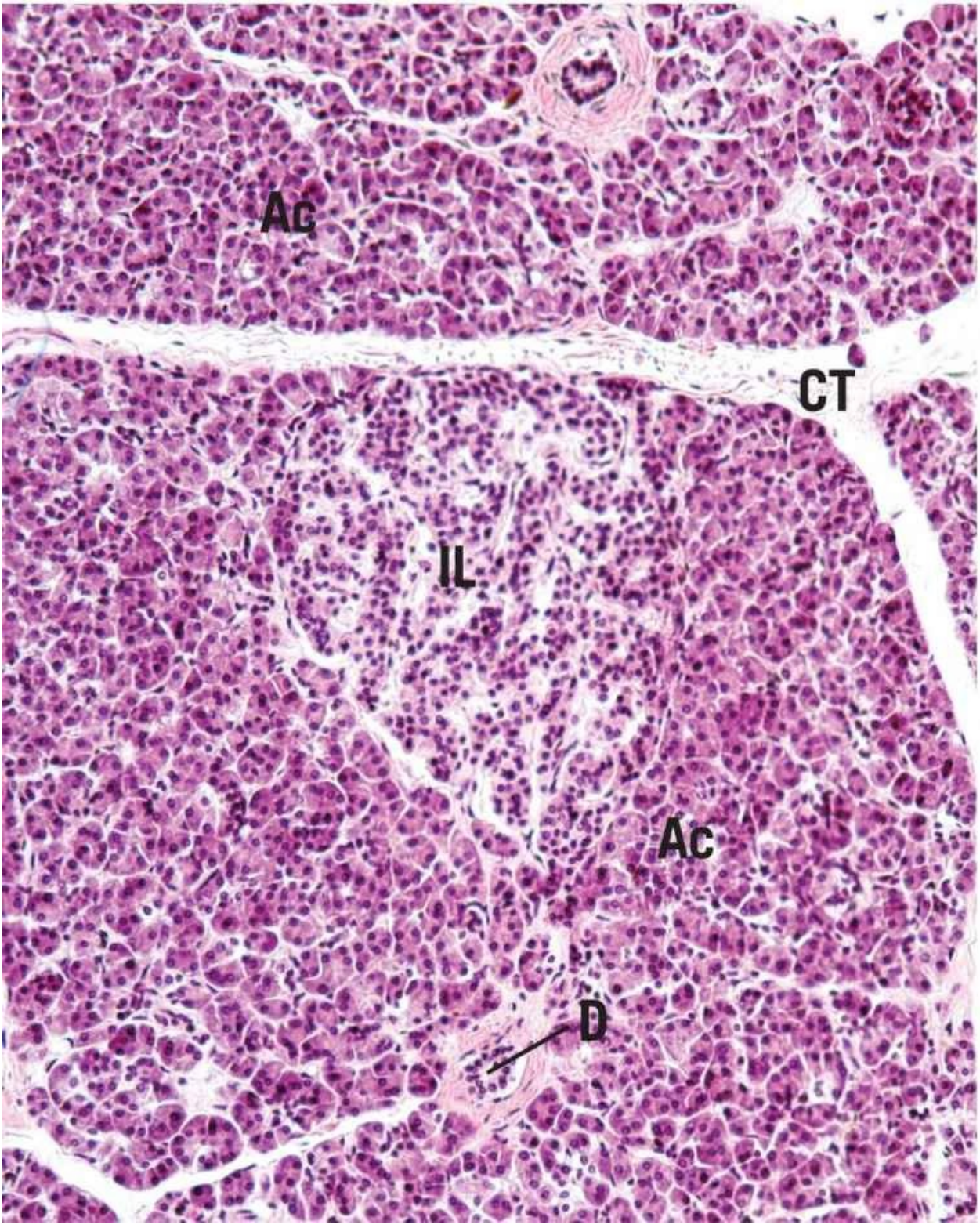

FIGURE 3

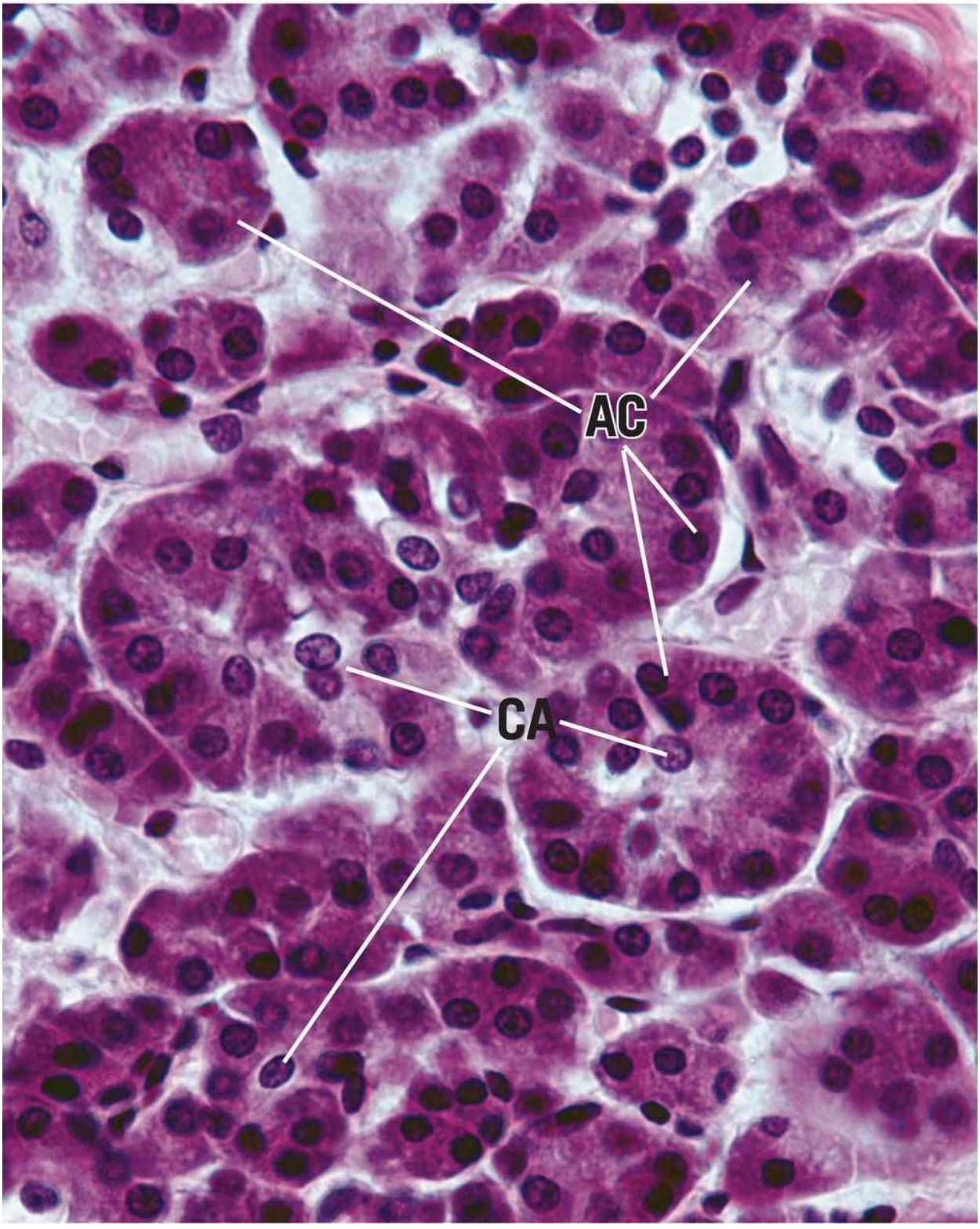

FIGURE 4

REVIEW PLATE 15-2

FIGURE 1 Liver. Human. Paraffin section. Best Carmine. Glycogen stain. ×270.

The portal area of the liver houses branches of the **hepatic artery** (HA), **bile ducts** (BD), **lymph vessels** (LV), and **portal vein** (PV). The **nuclei** (N) of the hepatocytes appear pale blue and the **glycogen deposits** (*arrow*) of these cells display a dark reddish color. The hepatocytes near the central vein (not shown) display a much reduced supply of glycogen.

FIGURE 2 Liver. Human. Paraffin section. Trichrome stain. ×270.

The region enclosed by the rectangle is the portal area and displays branches of the **bile ducts** (BD), **hepatic artery** (HA), and **portal vein** (PV). The collagen of the connective tissue elements stains greenish-blue with this stain, as is evident both in the portal area and in **Glisson's capsule** (GC). The plates of **hepatocytes** (H) stain red and the **sinusoids** (Si) appear to be empty.

FIGURE 3 Liver. Dog. Paraffin section. Injected with India ink ×270.

This is the area of the **central vein** (CV) of the liver of a dog injected with India ink. The **plates of hepatocytes** (LP) radiate from the central vein and **liver sinusoids** (Si) deliver their blood into the central vein. Observe that the **Kupffer cells** (KC) phagocytose the India ink and are, therefore, evident as black smudges lining the hepatic sinusoids.

FIGURE 4 Gallbladder. Human. Paraffin section. ×132.

The **lumen** (L) of the empty gallbladder is lined by a mucosa that is highly

folded (as in this photomicrograph); however, when the gallbladder is filled with bile, the mucosal folding is greatly reduced. Observe the **simple columnar epithelium** (E) and the underlying **connective tissue** (CT), frequently referred to as the lamina propria. Deep to the mucosa is a thin **smooth muscle** (SM) layer that is responsible for the emptying of the bile into the duodenum.

KEY

BD	bile duct	**GC**	Glisson's capsule	**LV**	lymph vessel
CT	connective tissue	**H**	hepatocyte	**N**	nucleus
CV	central vein	**HA**	hepatic artery	**PV**	portal vein
E	simple columnar epithelium	**KC**	Kupffer cell	**Si**	sinusoid
		L	lumen	**SM**	smooth muscle layer

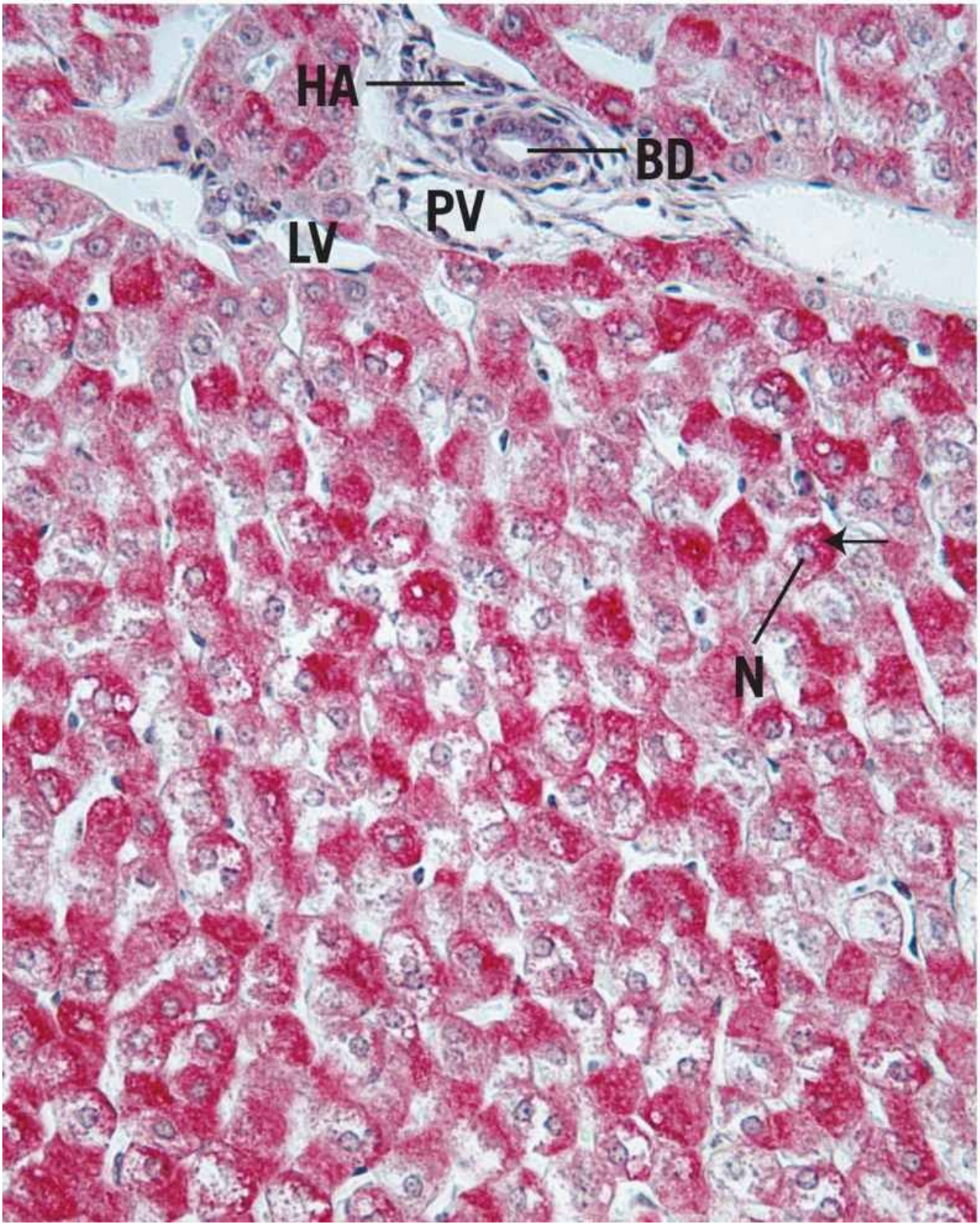

FIGURE 1

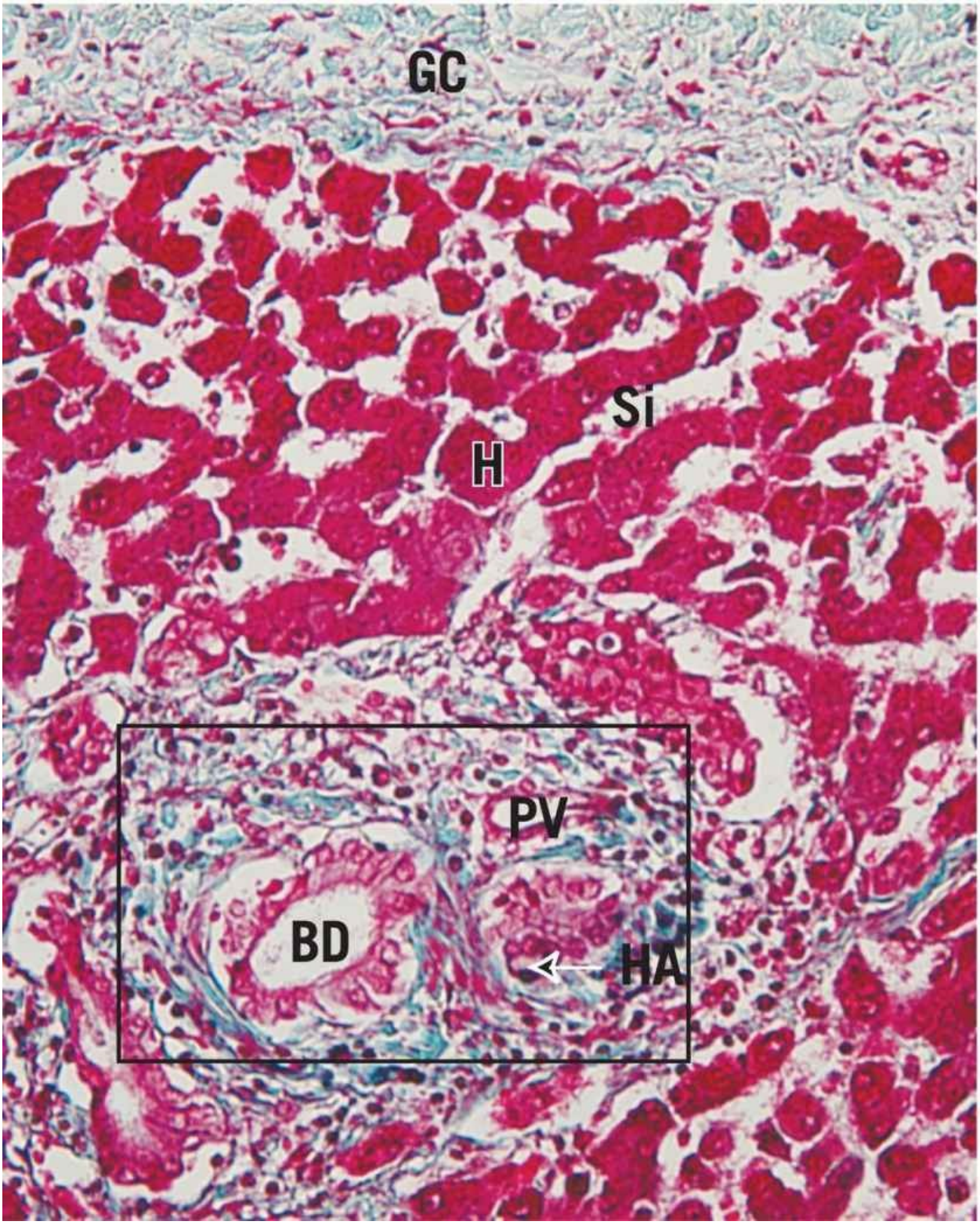

FIGURE 2

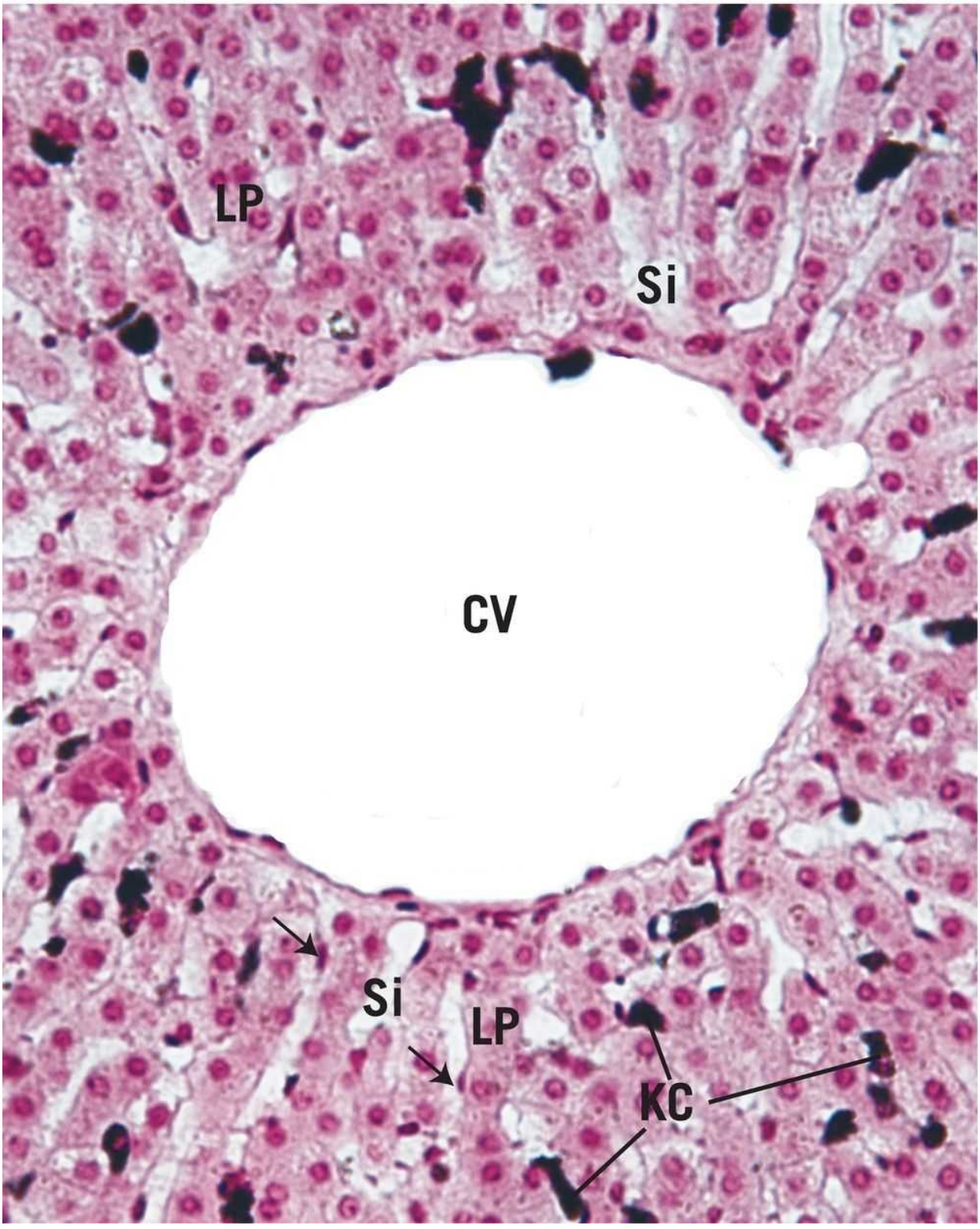

FIGURE 3

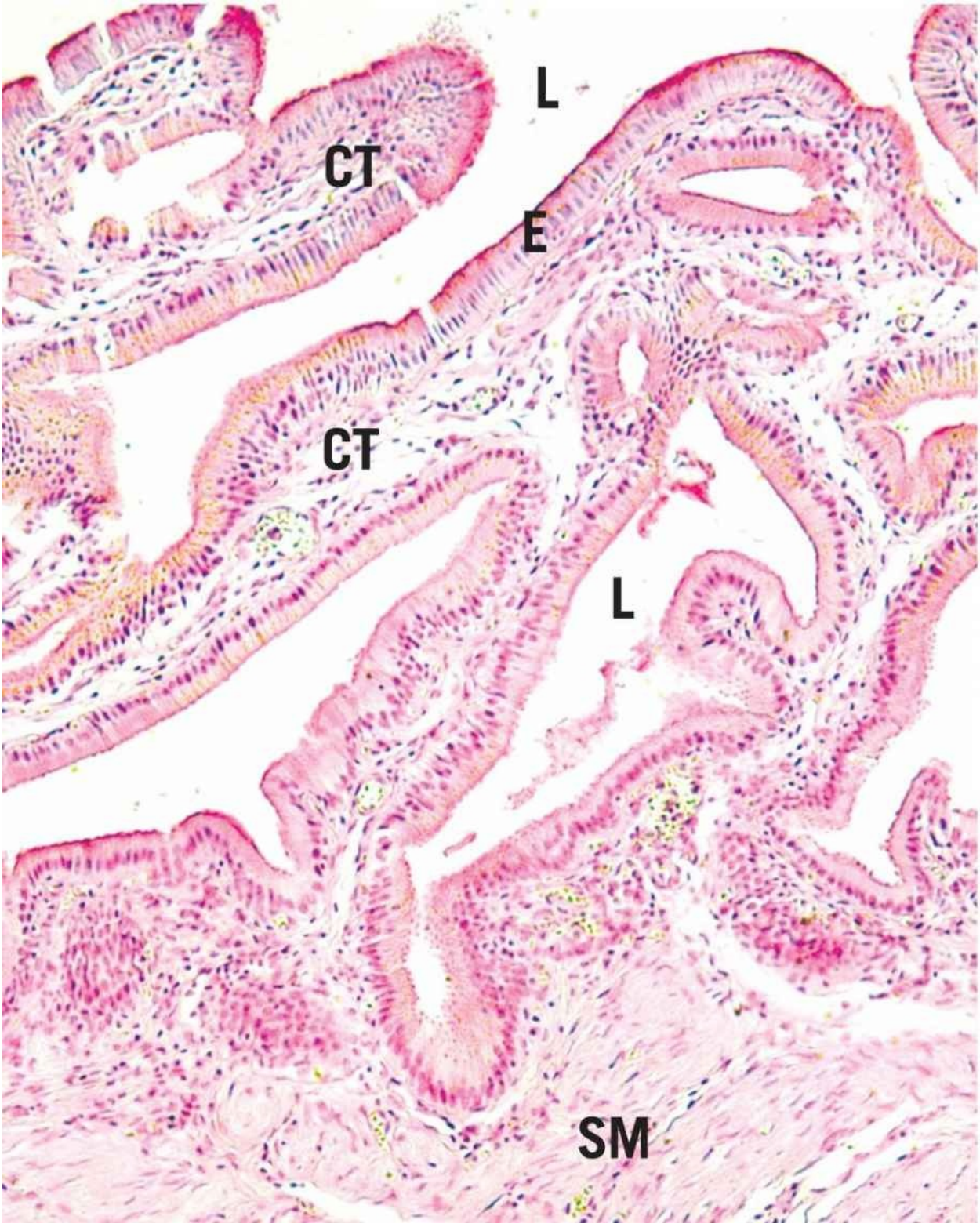

FIGURE 4

Summary of Histological Organization

I. MAJOR SALIVARY GLANDS

Three **major salivary glands** are associated with the oral cavity. These are the **parotid**, **submandibular**, and **sublingual glands**.

A. Parotid Gland

The **parotid gland** is a purely serous **compound tubuloalveolar gland** whose **capsule** sends **septa** (frequently containing adipose cells) into the substance of the gland, dividing it into **lobes** and **lobules**. **Serous acini**, surrounded by **myoepithelial cells**, deliver their secretions into **intercalated ducts**.

B. Submandibular Gland

This compound **tubuloalveolar gland** is mostly **serous**, although it contains enough **mucous units**, capped by **serous demilunes**, to manufacture a mixed secretion. **Acini** are surrounded by **myoepithelial** (**basket**) **cells**. The **capsule** sends **septa** into the substance of the gland, subdividing it into **lobes** and **lobules**. The **duct** system is extensive.

C. Sublingual Gland

The **sublingual gland** is a **compound tubuloalveolar gland** whose capsule is not very definite. The gland produces a **mixed** secretion, possessing mostly **mucous acini** capped by **serous demilunes** and surrounded by **myoepithelial** (**basket**) **cells**. The **intralobular duct** system is not very extensive.

II. PANCREAS

The **exocrine pancreas** is a **compound tubuloalveolar serous gland** whose connective tissue **capsule** sends **septa** to divide the parenchyma into lobules.

Acini present **centroacinar cells**, the beginning of the ducts that empty into **intercalated ducts**, which lead to **intralobular**, then **interlobular ducts**. The **main duct** receives secretory products from the interlobular ducts. The **endocrine pancreas** with its **islets of Langerhans** (composed mostly of **A**, **B**, **G**, and **D cells**) are scattered among the serous acini.

III. LIVER

A. Capsule

Glisson's capsule invests the liver and sends **septa** into the substance of the liver at the **porta hepatis** to subdivide the parenchyma into lobules.

B. Lobules

1. Classical Lobule

Classical lobules are hexagonal with **portal areas** (**triads**) at the periphery and a **central vein** in the center. **Trabeculae** (**plates**) of liver cells anastomose. **Sinusoids** are lined by **sinusoidal lining cells** and **Kupffer cells** (macrophages). Within the **space of Disse**, **fat-accumulating cells** may be noted. **Portal areas** housing **bile ducts**, **lymph vessels**, and branches of the **hepatic artery** and the **portal vein** are surrounded by **terminal plates** composed of **hepatocytes**. Bile passes peripherally within **bile canaliculi**, intercellular spaces between liver cells, to enter **bile ductules**, then **canals of Hering** (and **cholangioles**), to be delivered to **bile ducts** at the portal areas.

2. Portal Lobule

The apices of triangular cross sections of **portal lobules** are **central veins**. Thus, **portal areas** form the centers of these lobules. The portal lobule is based on bile flow.

3. Acinus of Rappaport (Liver Acinus)

The **acinus of Rappaport** in section is a diamond-shaped area of the liver whose long axis is the straight line between neighboring **central veins** and whose short axis is the intersecting line between neighboring portal areas. The liver acinus is based on **blood flow**.

IV. GALLBLADDER

The **gallbladder** is connected to the liver via its **cystic duct**, which joins the **common hepatic duct**.

A. Epithelium

The gallbladder is lined by a **simple columnar epithelium**.

B. Lamina Propria

The **lamina propria** is thrown into intricate folds that disappear in the distended gallbladder. **Rokitansky-Aschoff sinuses** (epithelial diverticula) may be present.

C. Muscularis Externa

The **muscularis externa** is composed of an obliquely oriented **smooth muscle** layer.

D. Serosa

Adventitia attaches the gallbladder to the capsule of the liver, whereas **serosa** covers the remaining surface.

CHAPTER 16

URINARY SYSTEM

CHAPTER OUTLINE

GRAPHICS

Graphic 16-1 Uriniferous Tubules p. 454
Graphic 16-2 Renal Corpuscle p. 455

TABLES

Table 16-1 Locations of the Various Regions of the Uriniferous Tubule p. 445
Table 16-2 Components, Location, and Function of the Glomerular Basement Membrane p. 446
Table 16-3 Functions of Intraglomerular Mesangial Cells p. 447
Table 16-4 The Renin–Angiotensin–Aldosterone System p. 450

PLATES

Plate 16-1 Kidney, Survey and General Morphology p. 456
Figure 1 Kidney cortex and medulla. Human
Figure 2 Kidney capsule
Figure 3 Kidney cortex. Human
Figure 4 Colored colloidin-injected kidney
Plate 16-2 Renal Cortex p. 458
Figure 1 Kidney cortical labyrinth
Figure 2 Kidney cortical labyrinth
Figure 3 Kidney cortical labyrinth
Figure 4 Juxtaglomerular apparatus
Plate 16-3 Glomerulus, Scanning Electron Microscopy (SEM) p. 460
Figure 1 Glomerulus (SEM)
Plate 16-4 Renal Corpuscle, Electron microscopy (EM) p. 461
Figure 1 Kidney cortex. Renal corpuscle (EM)
Plate 16-5 Renal Medulla p. 462
Figure 1 Renal medulla
Figure 2 Renal papilla. Human, Electron Microscopy (EM) x.s.
Figure 3 Renal papilla
Figure 4 Renal medulla
Plate 16-6 Ureter and Urinary Bladder p. 464
Figure 1 Ureter. Human x.s.
Figure 2 Ureter x.s.
Figure 3 Urinary bladder
Figure 4 Urinary bladder
Review Plate 16-1 p. 466
Figure 1 Kidney cortex. Human. Paraffin section
Figure 2 Kidney cortex. Human. Paraffin section
Figure 3 Kidney medulla. Human. Paraffin section l.s.
Figure 4 Renal papilla. Human. Paraffin section
Review Plate 16-2 p. 468
Figure 1 Urinary bladder. Human. Paraffin section
Figure 2 Urinary bladder. Human. Paraffin section

The urinary system, composed of the kidneys, ureters, urinary bladder, and urethra, functions in the formation of urine, regulation of blood pressure and fluid volume of the body, acid-base balance, and formation and release of certain

hormones.

The functional unit of the kidney is the **uriniferous tubule** (see Graphic 16-1 and Table 16-1), consisting of the **nephron** and the **collecting tubule**, each of which is derived from a different embryologic primordium.

Table 16-1 Locations of the Various Regions of the Uriniferous Tubule

Location	Region of the Uriniferous Tubule
Cortical labyrinth	Renal corpuscle Proximal convoluted tubule Distal convoluted tubule Connecting tubule/arched collecting tubule
Medullary ray	Pars recta of proximal tubule Pars recta of distal tubule Collecting tubules (cortical collecting tubules)
Medulla	Pars recta of proximal tubules Pars recta of distal tubules Descending and ascending thin limbs of Henle's loop Henle's loop Medullary collecting tubules Papillary ducts

Kidney

The **kidneys** possess a convex and a concave border, the latter of which is known as the **hilum**. It is here that arteries enter and the ureter and veins leave the kidney. Each kidney has a **capsule,** which has two layers, the **outer fibrous layer** and an **inner cellular layer**.

- The outer fibrous layer is composed of type I and type III collagen and occasional fibroblasts.
- The inner cellular layer also consists of types I and III collagen but also possesses myofibroblasts.

The kidney is divided into a **cortex** and a **medulla**.

- The **cortex** is said to have two components, the cortical labyrinth and the medullary rays (see Table 16-1).
  - The **cortical labyrinth** is composed of the **renal corpuscles** and the **convoluted tubular portions of the nephron**.
  - Each **medullary ray** is an extension of the renal medulla into the cortex, where it forms the core of a kidney **lobule**.
    - Each of the 500 or so medullary rays is composed of pars recta of proximal and distal convoluted tubules as well as of collecting tubules.
- The **medulla** is composed of 10 to 18 **renal pyramids**, each of which is said to constitute a **lobe** of the kidney.
  - The apex of each pyramid is perforated by 15 to 20 **papillary ducts** (of Bellini) at the **area cribrosa**.
  - The region of the medulla between neighboring renal pyramids is occupied by cortical-like material known as **renal columns** (of Bertin).

The vascular supply of the kidney must be appreciated in order to understand the histophysiology of the kidney. Each kidney is supplied by a **renal artery**, a direct branch of the abdominal aorta. This vessel subdivides into several major branches as it enters the hilum of the kidney each of which subsequently divides to give rise to two or more **interlobar arteries**.

- **Interlobar arteries** pass between neighboring pyramids toward the cortex and, at the corticomedullary junction, give rise to
- **arcuate arteries** that follow the base of the pyramid.
- Small, **interlobular arteries** derived from arcuate arteries enter the cortical labyrinth, equidistant from neighboring medullary rays, to reach the **renal capsule**.
- Along the extent of the interlobular arteries, smaller vessels, known as **afferent glomerular arterioles**, arise, become enveloped by **Bowman's capsule** of the nephron**,** and form a capillary plexus known as the

glomerulus.

- Collectively, Bowman's capsule and the glomerulus are referred to as the **renal corpuscle** (see Graphic 16-2).

- **Efferent glomerular arterioles** drain the glomerulus, passing into the cortex,
  - where they form the **peritubular capillary network**, or
  - into the medulla as **arteriolae rectae spuriae**, a part of the vasa recta.
- The interstitium of the cortical labyrinth and the capsule of the kidney are drained by **interlobular veins**, most of which enter the **arcuate veins**, tributaries of the **interlobar veins**.
- Blood from the interlobar veins enters the **renal vein**, which delivers its blood to the inferior vena cava.

Uriniferous Tubule

The functional unit of the kidney is the **uriniferous tubule**, consisting of the **nephron** and the **collecting tubule**, each of which is derived from a different embryologic primordium.

Nephron

There are two types of nephrons (although some authors describe a third type), classified by the location of their renal corpuscles in the kidney cortex:

- **juxtamedullary nephrons**, possessing long thin limbs of Henle's loop, and
- **cortical (subcapsular) nephrons**, located just beneath the capsule.
- Some authors additionally classify the **midcortical (intermediate) nephrons** whose renal corpuscles are located in the midcortical region, but in this Atlas they are considered to belong to the cortical group of nephrons.

It is the long thin limbs of Henle's loop that assist in the establishment of a concentration gradient in the renal medulla, permitting the formation of hypertonic urine (a process that is described below), and it is only the juxtamedullary nephron that will be described in detail and will be referred to as “the nephron.”

Bowman's Capsule and Glomerulus

The nephron begins at **Bowman's capsule**, a distended, blindly ending invaginated region of the tubule.

- The outer layer of this capsule, known as the parietal layer, is composed of a simple squamous epithelium.
- The simple squamous epithelium of the inner, **visceral layer** becomes modified to form cells, known as **podocytes**, which have a number of larger and smaller processes.
    - The larger of these, the **primary (major) processes,** form secondary processes and terminal **pedicels**, which wrap around the glomerular capillaries.
    - The spaces between adjoining pedicels, known as **filtration slits**, are bridged by thin **slit diaphragms** that extend from one pedicel to the next.
    - Pedicels are richly endowed with actin filaments permitting slight movement of the pedicels to adjust the size of the filtration slits.
- **Glomerular capillaries** are fenestrated with large pores (60 to 90 nm in diameter) lacking diaphragms (see Graphic 16-2). The endothelial cell membranes possess aquaporin-1 channels designed for the rapid passage of water through them.
- A thick **glomerular basal lamina** (see Table 16-2), manufactured by the podocytes and the endothelial cells of the glomerular capillary, is interposed between them. Fluid from the glomerulus, known as the **ultrafiltrate**, enters **Bowman's space**, the space between the parietal and visceral layers of Bowman's capsule.
- Interstitial tissue composed of **intraglomerular mesangial cells** (see Table 16-3) and **extraglomerular mesangial cells** and the extracellular matrix they manufacture is also associated with the glomerulus.
    - Intraglomerular mesangial cells share the basal lamina of the glomerular capillaries.
- The ultrafiltrate from the glomerular capillaries enters **Bowman's** (**urinary**) **space** by passing through the **filtration barrier** and is drained from there by the **neck of the proximal tubule.** The simple cuboidal epithelium of the proximal tubule adjoins the simple squamous epithelium of the parietal layer of Bowman's capsule.

Table 16-2 Components, Location, and Function of the Glomerular Basement Membrane

Region of the Basement Membrane	Location	Components	Function
Lamina rara externa	Adjacent to the podocyte	Laminin, fibronectin, entactin, and very rich in heparan sulfate	Retards movement of negatively charged molecules
Lamina densa	Between the two laminae rarae	Type IV collagen	Filters plasma to form ultrafiltrate
Lamina rara interna	Adjacent to the capillary endothelium	Laminin, fibronectin, entactin, and very rich in heparan sulfate	Retards movement of negatively charged molecules

Table 16-3 Functions of Intraglomerular Mesangial Cells

Phagocytosis of glomerular basement membrane and molecules trapped in it (69,000 Da or greater)
Physically support podocytes and their primary and secondary processes
Secretion of cytokines (e.g., PDGF, IL-1) to facilitate repair of damaged glomerular components
Contractile elements assist in reducing the luminal diameter of glomerular capillaries to increase filtration rate

PDGF, platelet-derived growth factor; IL-1, interleukin-1.

Proximal Tubule

The **proximal tubule** is composed of two regions, the **proximal convoluted tubule** and the **pars recta of the proximal tubule** (also known as the **descending thick limb of Henle's loop**).

- The cells of the proximal convoluted tubule possess an extensive **brush border** (**microvilli**) on their luminal surface.
    - Their lateral and basal plasma membranes are considerably convoluted, and the lateral membranes form numerous interdigitations with membranes of adjoining cells.
    - The exaggerated folding of the basal plasmalemma presents a region

rich in mitochondria and provides a striated appearance when viewed with the light microscope.

- The cells of the straight portion, or **pars recta**, of the proximal tubules are histologically similar to those of the convoluted portion; however, their brush borders become shorter at the distal terminus of the proximal tubule where it joins the descending thin limb of Henle's loop.

Thin Limbs of Henle's Loop

The thin limbs of Henle's loop have three components, the descending thin limb, Henle's loop, and the ascending thin limb.

- The **descending thin limb** of juxtaglomerular nephrons extends to the apex of the medullary pyramid (those of midcortical and cortical nephrons are very short and will not be discussed).
- **Henle's loop** is near the apex of the medullary pyramid and it connects the descending and ascending thin limbs in a hairpin-like loop.
- The **ascending thin limb of Henle's loop** parallels the descending thin limb as the cortical-ward continuation of Henle's loop.
- The descending and ascending thin limbs of Henle's loop are composed of simple squamous epithelial cells (types I to IV) whose structure varies according to their permeability to water, organelle content, and complexity of tight junctions. Type I cells are present only in cortical nephrons, whereas type II, III, and IV cells are present in juxtaglomerular nephrons. The continuation of the ascending thin limb is the next region of the nephron, the pars recta of the distal tubule.

Distal Tubule

The **distal tubule** has two regions, the **pars recta of the distal tubule**, also known as the **ascending thick limb of Henle's loop**, and the **distal convoluted tubule**. Since the present discussion follows the path of the nephron and the ascending thin limb of Henle's loop ends in the pars recta of the distal tubule, the pars recta is discussed first.

- The **ascending thick limb of Henle's loop**, also known as the **pars recta of the distal tubule**, is composed of simple cuboidal cells that resemble the cells of the proximal tubule, except that they are shorter and do not possess as an extensive component of microvilli.
    - The pars recta of the distal tubule begins much *deeper in the medulla*

than the end of the pars recta of the proximal tubule.
    - The pars recta of the distal tubule ascends into the cortex to contact the afferent and efferent glomerular arteriole *of its own renal corpuscle*.
- Cells of the distal tubule that contact the afferent (and efferent) glomerular arteriole are modified, in that they are thin, tall cuboidal cells whose nuclei are close to one another. This region is referred to as the **macula densa** of the distal tubule.
    - Cells of the macula densa communicate with modified smooth muscle cells, **juxtaglomerular (JG) cells**, of the afferent (and efferent) glomerular arterioles.
    - The macula densa and the JG cells together form the **juxtaglomerular apparatus**.
        - The **extraglomerular mesangial cells**, modified interstitial tissue cells, also known as **lacis cells**, are likewise considered to belong to the juxtaglomerular apparatus.
- The **distal convoluted tubule** is shorter than the proximal convoluted tubule; therefore, in any histological section of the renal cortex, there are fewer profiles of it surrounding the renal corpuscle. The cells of the distal convoluted tubule resemble those of the pars recta of the distal tubule.

Collecting Tubules

Collecting tubules are not part of nephrons; they begin at the terminal ends of distal convoluted tubules as either **connecting tubules** or **arched collecting tubules.** Several distal convoluted tubules join each **collecting tubule**, which is composed of a simple cuboidal epithelium whose lateral cell membranes are clearly evident with the light microscope.

- The collecting tubules have two components,
    - the **cortical collecting tubules**, which descend from the medullary rays of the cortex to enter the renal pyramids of the medulla;
    - as they enter the medulla, they are known as **medullary collecting tubules**.
- Several medullary collecting tubules merge to form the **papillary ducts** (**ducts of Bellini**), which terminate at the area cribrosa.

The cuboidal cells of the collecting tubule are of two types, the lightly staining principal cells and the intercalated cells that stain darker.

- **Principal cells** (**light cells**) possess a single, nonmotile, apically situated cilium that probably functions as a mechanosensor that monitors fluid flow along the lumen of the tubule. They possess **ADH-sensitive** (**antidiuretic hormone-sensitive**) **aquaporin-2 channels** that permit the cell to be permeable to water.
- **Intercalated cells** (**dark cells**) are fewer in number and are of two types, α and β:
  - Type α cells secrete H^+ into the tubular lumen.
  - Type β cells resorb H^+ and secrete HCO_3^-.
  - Therefore, the former acidify urine whereas the latter function in making the urine less acidic.
- The **papillary ducts** then deliver the urine formed by the uriniferous tubule to the intrarenal passage, namely, the **minor calyx**, to be drained into a **major calyx** and then into the **pelvis** of the **ureter**.

These excretory passages, lined by **transitional epithelium**, possess a fibroelastic subepithelial connective tissue, a smooth muscle tunic composed of **inner longitudinal** and **outer circular** layers, as well as a fibroelastic adventitia.

Extrarenal Excretory Passages

The **extrarenal excretory passages** consist of the ureters, urinary bladder, and urethra.

- The ureters and bladder are also lined by transitional epithelia.
- The **ureters** possess a fibroelastic lamina propria and two to three layers of smooth muscle, arranged as above. The third muscle layer, the **outermost longitudinal layer**, appears in the lower one-third of the ureter as it approaches the urinary bladder.
- The **transitional epithelial lining** of the **bladder** and of the other urinary passages offers an impermeable barrier to urine.
- To be able to perform its function, the plasma membrane of the surfacemost cells is thicker than the average plasma membrane and is composed of a lattice structure consisting of hexagonally arrayed elements.
- Furthermore, since cells of the transitional epithelium must line an ever

larger surface as the urinary bladder distends, the plasma membrane is folded in a mosaic-like fashion.

  - Folding occurs at the **interplaque regions**, whereas the thickened **plaque regions** present **vesicular profiles**, which probably become unfolded as urine accumulates in the bladder.

- The subepithelial connective tissue of the bladder is composed, according to most authors, of a lamina propria and a submucosa.
- The three smooth muscle layers are extensively interlaced, making them indistinguishable in some areas.
- The **urethra** of the male differs from that of the female not only in its length but also in its function and epithelial lining.

  - The lamina propria of both sexes contains mucous **glands of Littré** and **intraepithelial glands**, which lubricate the lining of the urethra, facilitating the passage of urine to the outside.

The urethra is described in Chapter 17, “Female Reproductive System,” and Chapter 18, “Male Reproductive System.”

Histophysiology

I. FORMATION OF THE ULTRAFILTRATE

Since the renal artery is a direct branch of the abdominal aorta, the two kidneys receive 20% of the total blood volume per minute.

- Most of this blood enters the glomeruli, where the high arterial pressure (~60 mm Hg) expresses approximately 10% of its fluid volume, 125 mL/min, into Bowman's spaces.
- Vascular pressure is opposed by two forces, the **colloid osmotic pressure** of the blood (~32 mm Hg) and the pressure exerted by the ultrafiltrate present in Bowman's space, known as the **oncotic pressure** (about 18 mm Hg).
- Therefore, the average **net filtration force**, expressing ultrafiltrate from the blood into Bowman's space, is relatively high, about 10 mm Hg.

The renal **filtration barrier**, composed of the fenestrated endothelial cell, the fused **basal laminae** of the podocyte and capillary, and the *diaphragm-bridged filtration slits* between pedicels, permits only the passage of water, ions, and small molecules into Bowman's space.

- The presence of the polyanionic **heparan sulfate** in the **lamina rara** of the basal lamina impedes the passage of large and negatively charged proteins through the barrier.
- Moreover, type IV collagen of the **lamina densa** acts as a molecular sieve and traps proteins larger than 69,000 Da.

To maintain the efficiency of the filtering system, **intraglomerular mesangial cells**

- phagocytose the lamina densa, which then is renewed by the combined actions of the podocytes and endothelial cells;
- form the mesangial matrix around themselves and release prostaglandins, interleukin-1, and other cytokines;
- have contractile properties that, by constricting the glomerulus, modulate blood pressure within the glomerular network; and
- form a structural support for the glomerulus.

The modified plasma that enters Bowman's space is known as the **ultrafiltrate**.

II. FUNCTION OF THE PROXIMAL TUBULE

In a healthy individual, cells of the **proximal tubule** resorbs approximately

- 65% to 80% of the water, sodium, and chloride,
- as well as 100% of the proteins, amino acids, and glucose from the ultrafiltrate.

The resorbed materials are eventually returned into the **peritubular capillary network** of the cortical labyrinth for distribution to the remainder of the body.

- The movement of sodium is via an active transport mechanism utilizing a **sodium-potassium-ATPase pump** in the basal plasmalemma, with chloride and water following passively.
- Since salt and water are resorbed in equimolar concentrations, the

osmolarity of the ultrafiltrate is ***not*** altered in the proximal tubule but remains the same as that of blood.

- The endocytosed proteins are degraded into amino acids that are also released into the renal interstitium for distribution by the vascular system.
- The proximal tubule also secretes organic acids, bases, and other substances into the ultrafiltrate.

III. FUNCTIONS OF THE THIN LIMBS OF HENLE'S LOOP

- The **descending thin limb of Henle's loop** is completely permeable to water, fairly permeable to urea, but only somewhat permeable to salts; hence, the ultrafiltrate in the lumen will attempt to equilibrate its osmolarity with the renal interstitium in its vicinity.
- The **ascending thin limb** is mostly impermeable to water but is relatively permeable to salts and urea; thus, the movement of water is impeded, but that of sodium, chloride, and urea is not.
- The ultrafiltrate will maintain the same osmolarity as the renal interstitium in its immediate surroundings as the concentration gradient decreases approaching the cortex. Because of the conditions of the renal interstitium, *sodium and chloride will leave* and *urea will enter* the lumen of the ascending thin limb of Henle's loop.

IV. FUNCTIONS OF THE DISTAL TUBULE

- The **pars recta** of the distal tubule (ascending thick limb of Henle's loop) is impermeable to water and urea but possesses **$Na^+/K^+/2Cl^-$ cotransporters** on the luminal surface of its cells that actively pump sodium, potassium, and chloride ions from the lumen into the cell.
- The basally located **Na^+/K^+ ATPase pump** transfers sodium out of the cell into the renal interstitium (and chloride follows to maintain electrical equilibrium). Additionally, the Na^+/K^+ ATPase pump, via an active transport, delivers potassium ions from the renal interstitium into the cell and sodium and chloride ions in the opposite direction, that is, from the cell into the renal interstitium.

- However, since water cannot enter or leave the lumen, the ultrafiltrate is **hypoosmotic** by the time it reaches the macula densa region.

As the ultrafiltrate ascends in the ascending thick limb of Henle's loop, the actions of the various ion pumps of these cells establish a gradient of ions concentration in the renal interstitium, where the highest concentration is deep in the medulla and the lowest concentration is at the corticomedullary junction.

Cells of the distal convoluted tubule possess **aldosterone receptors**. In the presence of aldosterone the distal convoluted tubule resorbs sodium ions from and secretes hydrogen, potassium, and ammonium ions into the ultrafiltrate, which it then delivers to the collecting tubule.

V. FUNCTION OF THE JUXTAGLOMERULAR APPARATUS (TABLE 16-4)

It is believed that the macula densa cells monitor the osmolarity and volume of the ultrafiltrate.

- If either the concentration of sodium is too low or the volume of the ultrafiltrate is too high, the **macula densa cells**, via gap junctions,
  - instruct the **juxtaglomerular cells** to release their stored proteolytic enzyme, renin, into the bloodstream and
  - instruct the smooth muscle cells of the afferent glomerular arterioles to relax thereby increasing blood flow into the glomerular capillary network.
- **Renin** cleaves two amino acids from the circulating **angiotensinogen**, changing it to **angiotensin I**, which, in turn, is cleaved by converting enzyme located on the luminal surfaces of capillaries (especially in the lungs), forming **angiotensin II**.
  - This powerful vasoconstrictor also prompts the release of the mineralocorticoid aldosterone from the suprarenal cortex and **antidiuretic hormone** (**ADH**) from the pars nervosa of the pituitary gland.
- **Aldosterone** binds to receptors on cells of the distal convoluted tubules, prompting them to resorb additional sodium (and chloride) from the ultrafiltrate. The addition of sodium to the extracellular compartment causes the retention of fluid with the subsequent elevation in blood pressure. The

function of **ADH** is described in the section below.

Table 16-4 The Renin–Angiotensin–Aldosterone System

High Ultrafiltrate Level in Pars Recta of Distal Tubule at the Macula Densa	Low Sodium Level in Pars Recta of Distal Tubule at the Macula Densa
Juxtaglomerular cells release renin, and smooth muscle cells of the afferent glomerular arterioles relax.	
Renin cleaves angiotensinogen to form angiotensin I.	
Angiotensin-converting enzyme cleaves angiotensin I to form angiotensin II	
Angiotensin II increases systemic vascular resistance, including that of the efferent glomerular arteriole	Angiotensin II causes release of aldosterone from the suprarenal cortex.
Glomerular filtration rate is increased.	Aldosterone prompts additional resorption of sodium and chloride from the ultrafiltrate located in the distal convoluted tubule.
Volume of ultrafiltrate is decreased at the collecting tubules.	More sodium is available for the bloodstream.

VI. CONCENTRATION OF URINE

A. Nephron (Countercurrent Multiplier System)

The concentration of urine occurs only in juxtamedullary nephrons, whose long thin limbs of Henle's loop function in the establishment of an **osmotic concentration gradient**. This gradient gradually increases from about 300 mOsm/L in the interstitium of the outer medulla to as much as 1,200 mOsm/L at the renal papilla.

- The luminally located $Na^+/K^+/2Cl^-$ cotransporters in conjunction with the basally located Na^+/K^+ ATPase pumps of the **ascending thick limb** of Henle's loop transfer chloride and sodium ions from the lumen into the renal interstitium.
- Water is not permitted to leave the **ascending thick limb**; hence, the salt concentration of the renal interstitium increases.
- Since the supply of sodium and chloride inside the **ascending thick limb** decreases as the ultrafiltrate proceeds toward the cortex (because it is constantly being removed from the lumen), less and less sodium and chloride is available for transport; consequently, the interstitial salt concentration decreases closer to the cortex.
- The osmotic concentration gradient of the inner medulla, deep to the junction of the thin and thick ascending limbs of Henle's loop, is controlled by **urea** rather than sodium and chloride.
- As the ultrafiltrate passes down the **descending thin limb** of Henle's loop, it

reacts to the increasing gradient of osmotic concentration in the interstitium.

- Water leaves, and a limited amount of salts enter the lumen, **reducing the volume** and **increasing the salt concentration** of the ultrafiltrate (which becomes **hypertonic**).
- In the **ascending thin limb** of Henle's loop, water is conserved but salts are permitted to leave the ultrafiltrate, decreasing its osmolarity and contributing to the maintenance of the osmotic concentration gradient.

B. Collecting Tubule

The ultrafiltrate that enters the collecting tubule is **hypoosmotic**. As it passes down the collecting tubule, it is subject to the increasing osmotic gradient of the renal interstitium.

If **antidiuretic hormone (ADH)** is released from the pars nervosa of the pituitary, the cells of the collecting tubule become permeable to water, which leaves the lumen of the collecting tubule, increasing the concentration of the urine. This water permeability is due to the binding of ADH to Gs protein–associated $\mathbf{V_2}$ **receptors** in the basal cell membranes of the **principal cells** of the collecting tubule. The binding activates the **Gs proteins**, which in turn activate **adenylate cyclase**, causing the ***insertion*** of **aquaporin channels** (AQP2, AQP3, and AQP4) into the *luminal cell membrane* of these cells. Water from the lumen of the collecting tubule can now enter the cell and immediately leave the cell (to enter the renal interstitium) at the *basal cell membrane* via aquaporin channels (APQ3 and APQ4) that are present in the basal membrane all the time (irrespective of ADH). In the absence of ADH, the cells of the collecting tubule are impermeable to water, and the urine remains **hypotonic**.

The collecting tubule is also responsible for permitting **urea** to diffuse into the interstitium of the **inner medulla**. The high interstitial osmolarity of this region is attributed to the urea concentration.

C. Vasa Recta (Countercurrent Exchange System)

The **vasa recta** assist in the maintenance of the osmotic concentration gradient of the renal medulla, since these capillary loops are completely permeable to salts and water. Thus, as the blood descends in the arteria recta, it becomes hyperosmotic, but as it ascends in the vena recta, its osmolarity returns to normal.

It is also important to realize that the arteria recta carries a smaller volume

than does the vena recta, permitting the removal of some of the fluid and salts transported into the renal interstitium by the uriniferous tubules.

CLINICAL CONSIDERATIONS

Odor and Color of Urine

The odor and color of urine may provide clues to the individual's disease state. Normal urine either is colorless or has a yellow color if the urine is concentrated. Similarly, dilute urine has very little odor, whereas concentrated urine has a pungent smell. If the color of urine is reddish, the individual may have porphyria or fresh blood in the urine; if the color is brown, the possibility is that breakdown by-products of damaged muscle or breakdown by-products of hemoglobin are in the urine. Black discoloration could be due to the presence of melanin pigment in the urine, whereas cloudy urine could be an indication of the presence of acidic crystals or the presence of pus derived from urinary tract infection. Additionally, certain medications can discolor the urine, and the patient should be warned in advance about the color change. Changes in the odor of urine can be due to diabetes that is not being controlled (a sweet odor); fetid odor could indicate the presence of a urinary tract infection; and a musty odor of urine in a young patient may suggest phenylketonuria.

Tubular Necrosis

Tubular necrosis may result in **acute renal failure**. Cells of the renal tubules either die by being poisoned due to exposure to toxic chemicals, such as mercury or carbon tetrachloride, or die because of severe cardiovascular shock that reduces blood flow to the kidneys. The dead cells become sloughed off and occlude the lumina of their tubules. If the basal laminae remain intact, epithelial cell division may be able to repair the damage in less than 3 weeks.

Acute Glomerulonephritis

Acute glomerulonephritis is usually the result of a localized beta Streptococcal infection in a region of the body other than the kidney (e.g., strep throat). Plasma cells secrete antibodies that complex with streptococcal antigens, forming an insoluble antigen-antibody complex that is filtered by the basal lamina between the podocytes and the endothelial cells of the glomerulus. As the immune complex builds up in the glomerular basal lamina, the epithelial cells and mesangial cells proliferate. Additionally, leukocytes accumulate in the

glomerulus, congesting and blocking it. Moreover, pharmacologic agents released at the site of damage cause the glomerulus to become leaky, and proteins, platelets, and erythrocytes may enter the glomerular filtrate. Usually after the acute inflammation abates, the glomeruli repair themselves and the normal kidney function returns. Occasionally, however, the damage is extensive and kidney function becomes permanently impaired.

Diabetes Insipidus

Diabetes insipidus occurs because of damage to the cells of the hypothalamus that manufacture ADH (antidiuretic hormone). The low levels of ADH interfere with the ability of the collecting tubules of the kidney to concentrate urine. The excess fluid loss in the formation of copious quantities of dilute urine results in **polydipsia** (excessive thirst) and dehydration.

Diabetic Glomerulosclerosis

Diabetes mellitus causes vascular pathologies that involve blood vessels throughout the body, including those of the glomerular capillary network where synthesis of the basement membrane components increases to such an extent that it interferes with normal filtration. Additionally, hypercellularity of the mesangial cell population also interferes with the function of the normal filtration barrier and sclerosis ensues. Electron micrography demonstrates that the lamina densa of the glomerular basal membrane may increase as much as tenfold, which becomes engorged with various plasma proteins. In the United States, approximately 35% of patients in end-stage renal disease suffer from diabetic glomerulosclerosis caused by both type I and type II diabetes mellitus.

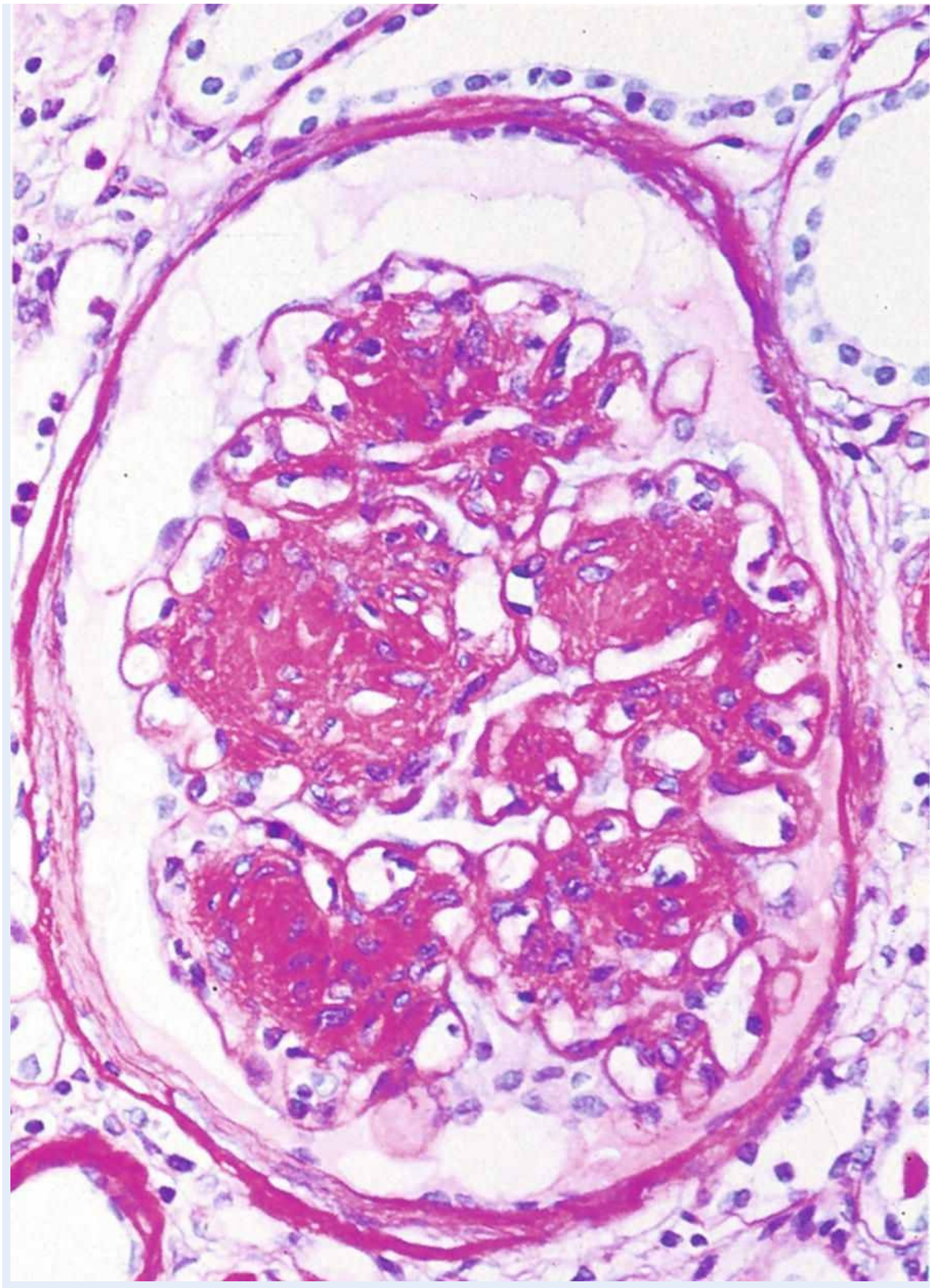

This figure is from the kidney of a patient with end-stage renal disease as a result of diabetes mellitus. Note that the glomerular capillaries are engorged with blood, the intraglomerular cell population is increased, and the glomerular basement membrane displays evidence of being thickened. (Reprinted from Rubin R, Strayer DS, et al., eds. Rubin's Pathology. Clinicopathologic Foundations of Medicine, 5th ed. Baltimore: Lippincott Williams & Wilkins, 2008. p. 709, with permission.)

Urate Nephropathy

Urate nephropathy is the deposition of uric acid crystals in the kidney tubules or in the renal interstitium as a result of elevated levels of uric acid in the blood. In most cases this condition is due to the patient suffering from primary gout; however, high uric acid blood levels also occur in cases of chemotherapy in cancer treatment as well as in patients who have reduced excretions of uric acid, such as in cases of lead poisoning. Although in most patients urate nephropathy is not life-threatening, it may result in acute renal failure with fatal consequences.

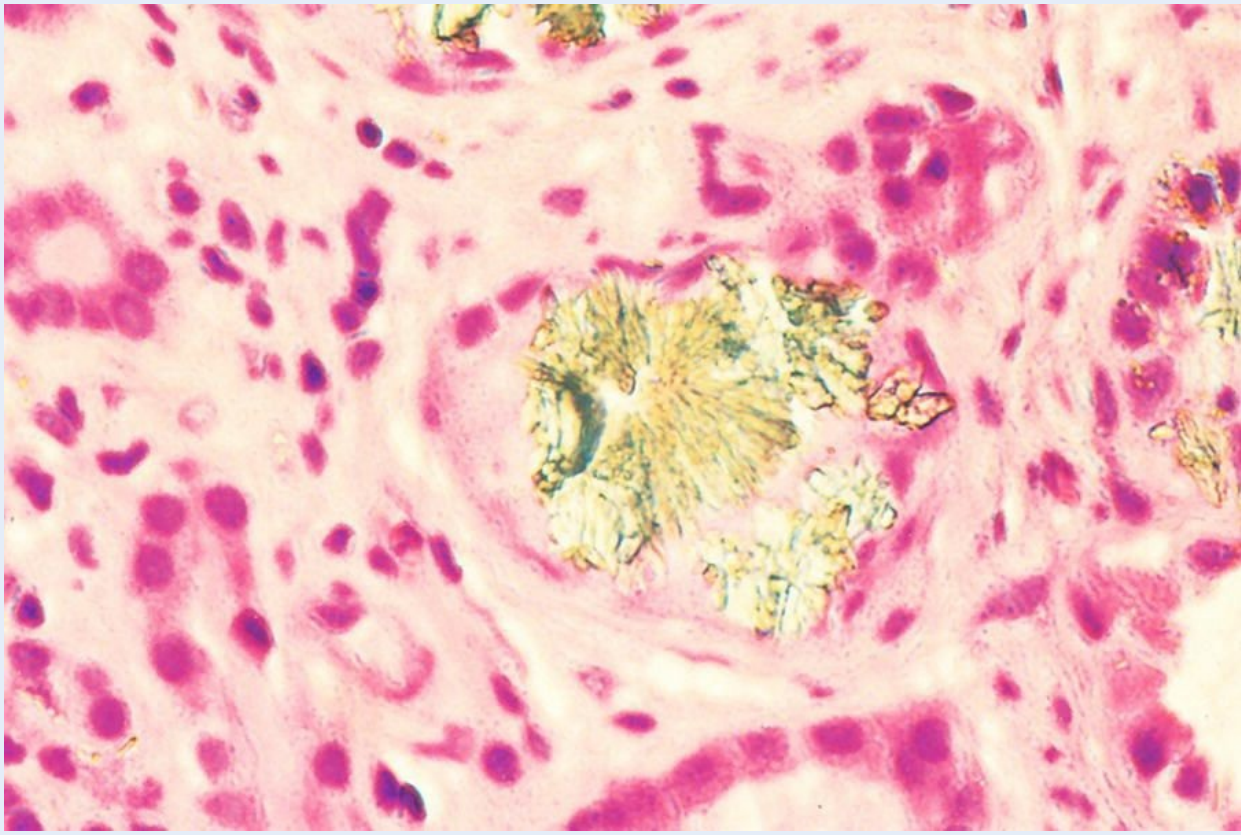

This figure is from the kidney of a patient demonstrating the deposition of uric

acid crystals in the collecting tubule, indicating that the individual is suffering from urate nephropathy. (Reprinted from Rubin E, Strayer DS, et al., eds. Rubin's Pathology. Clinicopathologic Foundations of Medicine, 7th ed. Baltimore: Lippincott Williams & Wilkins, 2014. p. 950, with permission.)

Kidney Stones

Kidney stones usually form due to the condition known as **hyperparathyroidism**, in which the formation of excess parathyroid hormone (PTH) by the parathyroid glands results in an increased level of osteoclastic activity. The resorption of bone and the increased absorption of calcium and phosphates from the gastrointestinal tract eventuate higher than normal blood calcium levels. As the kidneys excrete higher than normal concentrations of calcium and phosphates, their presence in the urine, especially under alkaline conditions, causes their precipitation in the kidney tubules. Continued accretion of these ions onto the crystal surface causes an increase in the size of the crystals, and they become known as **kidney stones**.

Cancers of the Kidney

Cancers of the kidney are usually solid tumors, whereas cysts of the kidney are usually benign. The most common symptom of kidney cancer is **blood in the urine**, although the amount of blood may be undetectable without a microscopic examination of the urine. Usually, kidney cancers are accompanied by pain and fever, but frequently, they are discovered by abdominal palpation during routine physicals when the physician detects a lump in the region of the kidney. Since kidney cancers spread early and usually to the lung, the prognosis is poor.

Bladder Cancer

Annually, there are more than 50,000 new cases of transitional cell carcinomas of the bladder in the United States. Interestingly, almost 65% of the affected individuals are male, and about half of these patients smoke cigarettes. The most prominent symptom of bladder cancer is blood in the urine, followed by burning sensation and pain on urination, as well as an increased frequency of the urge to urinate. Although these symptoms are frequently confused with cystitis, the condition becomes suspicious once the antibiotics fail to alleviate the problem and cytology of the urine demonstrates the presence of cancerous transitional cells. If caught early, before the carcinoma invades the deeper tissues, the survival rate is as great as 95%; however, if the tumor is a rapidly

dividing one that invades the muscular layers of the bladder and reaches the lymph nodes, the 5-year survival rate drops to less than 45%.

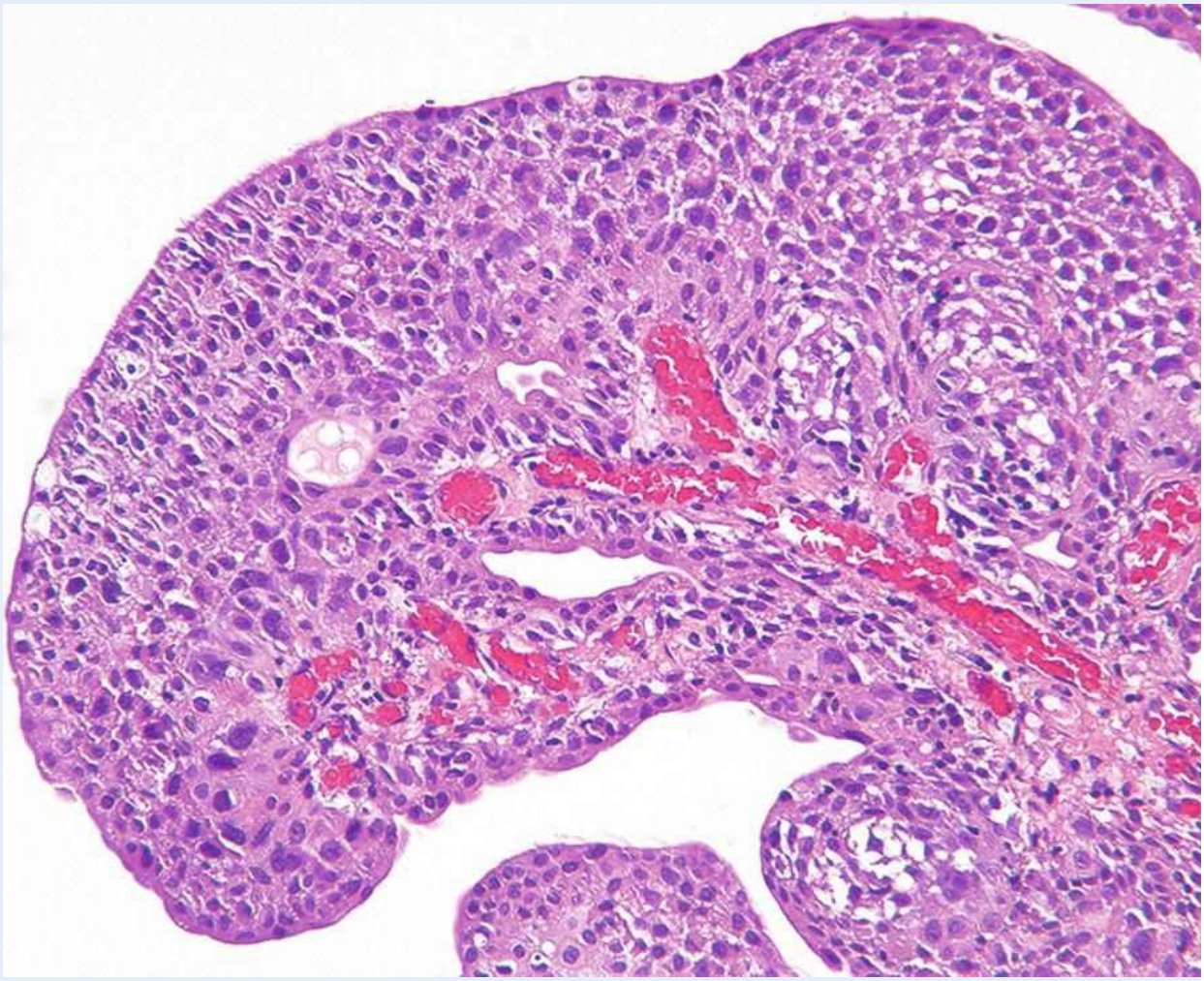

This figure is from a urinary bladder with high-grade papillary urothelial carcinoma. Note that the transitional epithelium is disorganized and the individual epithelial cells display dense, pleomorphic nuclei. (Reprinted from Rubin E, Strayer DS, et al., eds. Rubin's Pathology. Clinicopathologic Foundations of Medicine, 7th ed. Baltimore: Lippincott Williams & Wilkins, 2014. p. 971, with permission.)

GRAPHIC 16-1 Uriniferous Tubules

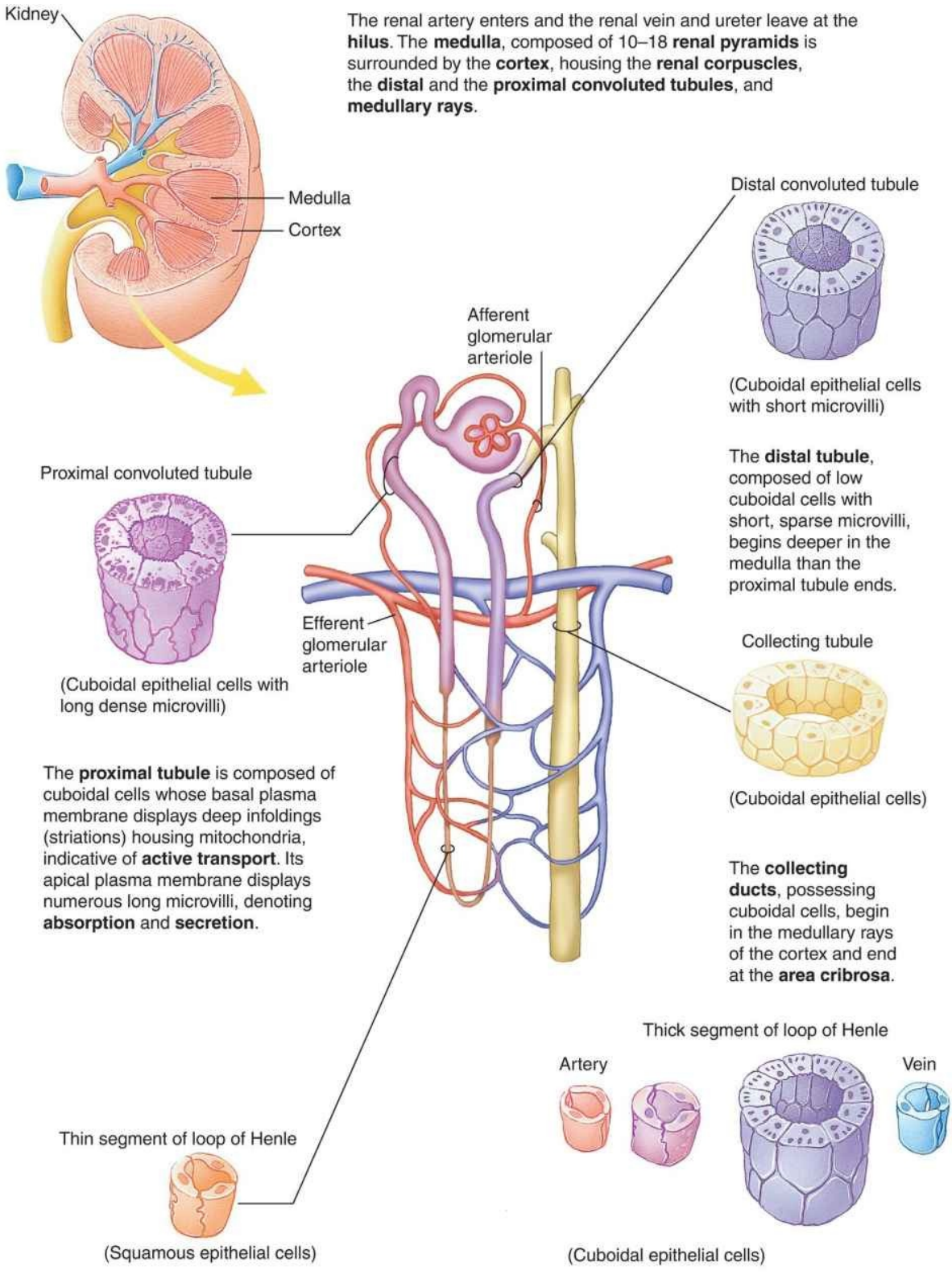
Kidney
The renal artery enters and the renal vein and ureter leave at the **hilus**. The **medulla**, composed of 10–18 **renal pyramids** is surrounded by the **cortex**, housing the **renal corpuscles**, the **distal** and the **proximal convoluted tubules**, and **medullary rays**.
Medulla
Cortex
Distal convoluted tubule
(Cuboidal epithelial cells with short microvilli)
Afferent glomerular arteriole
The **distal tubule**, composed of low cuboidal cells with short, sparse microvilli, begins deeper in the medulla than the proximal tubule ends.
Proximal convoluted tubule
(Cuboidal epithelial cells with long dense microvilli)
Efferent glomerular arteriole
Collecting tubule
(Cuboidal epithelial cells)
The **proximal tubule** is composed of cuboidal cells whose basal plasma membrane displays deep infoldings (striations) housing mitochondria, indicative of **active transport**. Its apical plasma membrane displays numerous long microvilli, denoting **absorption** and **secretion**.
The **collecting ducts**, possessing cuboidal cells, begin in the medullary rays of the cortex and end at the **area cribrosa**.
Thick segment of loop of Henle
Artery
Vein
Thin segment of loop of Henle
(Squamous epithelial cells)
(Cuboidal epithelial cells)
The **thin limbs of the Henle's loop**, composed of squamous cells, are long in juxtamedullary and extremely short in cortical nephrons.
The **arteria recta** of the **vasa recta** originates as a branch of the **efferent glomerular arteriole** of juxtamedullary nephrons. Its counterpart from cortical nephrons establishes the **peritubular capillary network** of the cortex.

GRAPHIC 16-2 Renal Corpuscle

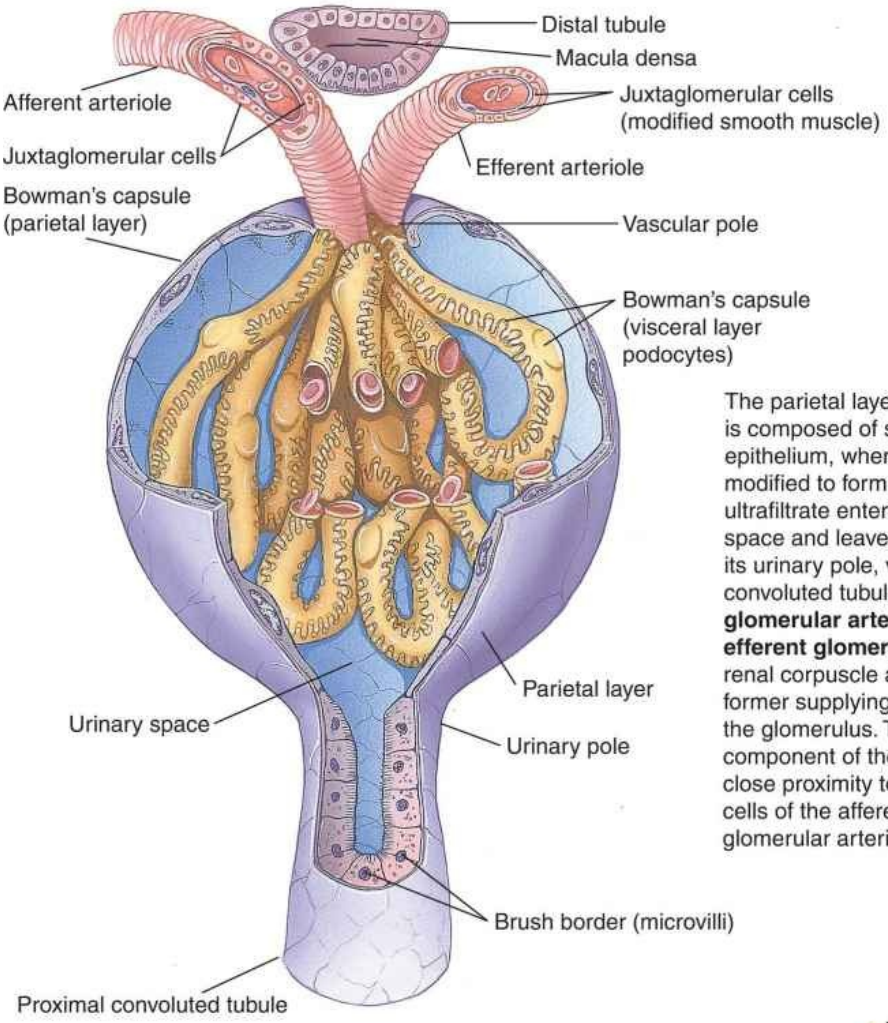

The parietal layer of **Bowman's capsule** is composed of simple squamous epithelium, whereas its visceral layer is modified to form podocytes. The ultrafiltrate enters **Bowman's (urinary)** space and leaves the renal corpuscle at its urinary pole, via the proximal convoluted tubule. The **afferent glomerular arteriole** enters and the **efferent glomerular** arteriole leaves the renal corpuscle at its **vascular pole**, the former supplying and the latter draining the glomerulus. The **macula densa** component of the distal tubule comes in close proximity to the juxtaglomerular cells of the afferent (and efferent) glomerular arterioles.

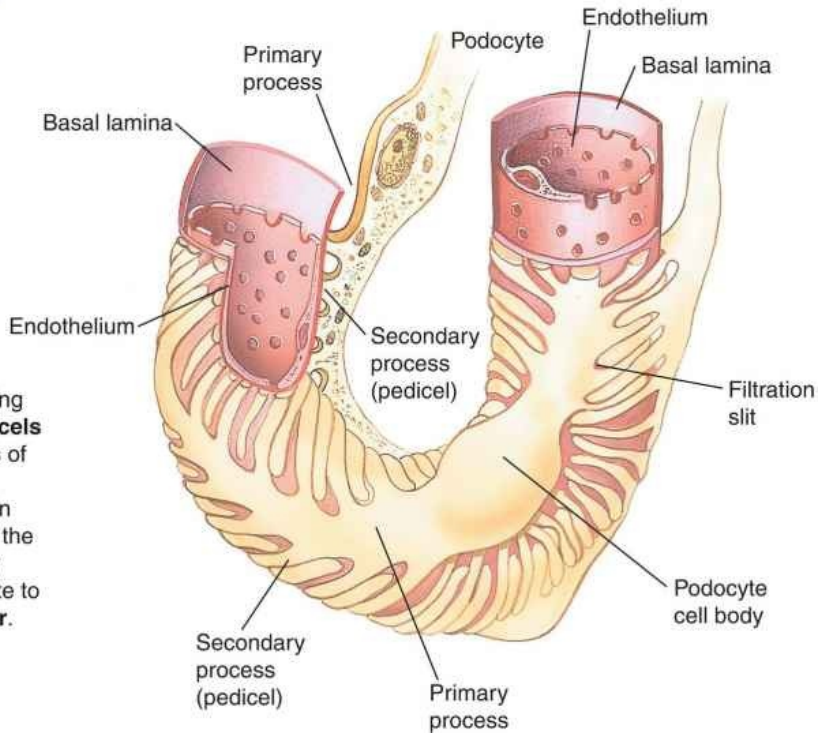

The fenestrated capillaries constituting the glomerulus are invested by **pedicels** arising from the **primary processes** of podocytes. Filtration slits between adjoining pedicles are bridged by thin diaphragms that, in association with the fused **basal laminae** of the capillary endothelium and podocyte, contribute to the formation of the **filtration barrier**.

PLATE 16-1 Kidney, Survey and General Morphology

FIGURE 1 Kidney cortex and medulla. Human. Paraffin section. ×14.

The kidney cortex and part of the medulla are presented at a low magnification to provide an insight into the cortical architecture. The **capsule** (Ca) appears as a thin, light line at the top of the photomicrograph. The darker area below it, occupying the top half of the photomicrograph, is the **cortex** (C); the lower lighter region is the **medulla** (M). Note that longitudinal rays of the medulla appear to invade the cortex; these are known as **medullary rays** (MR). The tissue between medullary rays appears convoluted and is referred to as the **cortical labyrinth** (CL). It is occupied by dense, round structures, the **renal corpuscles** (RC). These are the first part of the nephrons, and their location in the cortex is indicative of their time of development as well as of their function. They are referred to as **superficial** (1), **midcortical** (2), or **juxtamedullary nephrons** (3). Each medullary ray and one-half of the cortical labyrinth on either side of it constitute a lobule of the kidney. The lobule extends into the medulla, but its borders are undefinable histologically (approximated by vertical lines). The large vessels at the corticomedullary junction are **arcuate vessels** (AV); those in the cortical labyrinth are **interlobular vessels** (IV).

FIGURE 2 Kidney capsule. Monkey. Plastic section. ×540.

The kidney is invested by a **capsule** (Ca) composed of dense collagenous connective tissue. The two layers of the capsule are clearly evident, in that the **outer layer** is paler and houses occasional **fibroblasts** (Fb) and the **inner layer** is thinner, darker in color, and, instead of fibroblasts, has **myofibroblasts** whose nuclei are plumper than those of fibroblasts. Although this structure is not highly vascular, it does possess some **capsular vessels** (CV). Observe the numerous red blood cells in the lumina of these vessels. The deeper aspect of the capsule possesses a rich **capillary network** (CN) that is supplied by the terminal branches of the interlobular arteries and is drained by the stellate veins, tributaries of the interlobular veins. Note the cross sections of the **proximal convoluted tubules** (PT).

FIGURE 3 Kidney cortex. Human. Paraffin section. ×132.

The various components of the cortical labyrinth and portions of two medullary rays are evident. The orientation of this photomicrograph is perpendicular to that of Figure 1. Note that two **renal corpuscles** (RC) in the center of the photomicrograph display a slight shrinkage artifact and thus clearly demonstrate **Bowman's space** (BS). The renal corpuscles are surrounded by cross sections of **proximal convoluted tubules** (PT), **distal convoluted tubules** (DT), and **macula densa** (MD). Since the proximal convoluted tubule is much longer than the convoluted portion of the distal tubule, the number of proximal convoluted tubule profiles around a renal corpuscle outnumbers the distal convoluted tubule profiles by approximately 7 to 1. The medullary rays contain the **pars recta** (PR) of the **proximal tubule**, the **ascending thick limbs of Henle's loop** (AT), and **collecting tubules** (CT).

FIGURE 4 Colored colloidin-injected kidney. Paraffin section. ×132.

This specimen was prepared by injecting the renal artery with colored colloidin, and a thick section was taken to demonstrate the vascular supply of the renal corpuscle. Each renal corpuscle contains tufts of capillaries, the **glomerulus** (G), which is supplied by the **afferent glomerular arteriole** (AA) and drained by the **efferent glomerular arteriole** (EA). Note that the outer diameter of the afferent glomerular arteriole is greater than that of the efferent glomerular arteriole; however, the diameters of the two lumina are about equal. It is important to realize that the glomerulus is an arterial capillary network; therefore, the pressure within these vessels is greater than that of normal capillary beds. This results in more effective filtration pressure. The large vessel on the lower right is an **interlobular artery** (IA), and it is the parent vessel of the afferent glomerular arterioles.

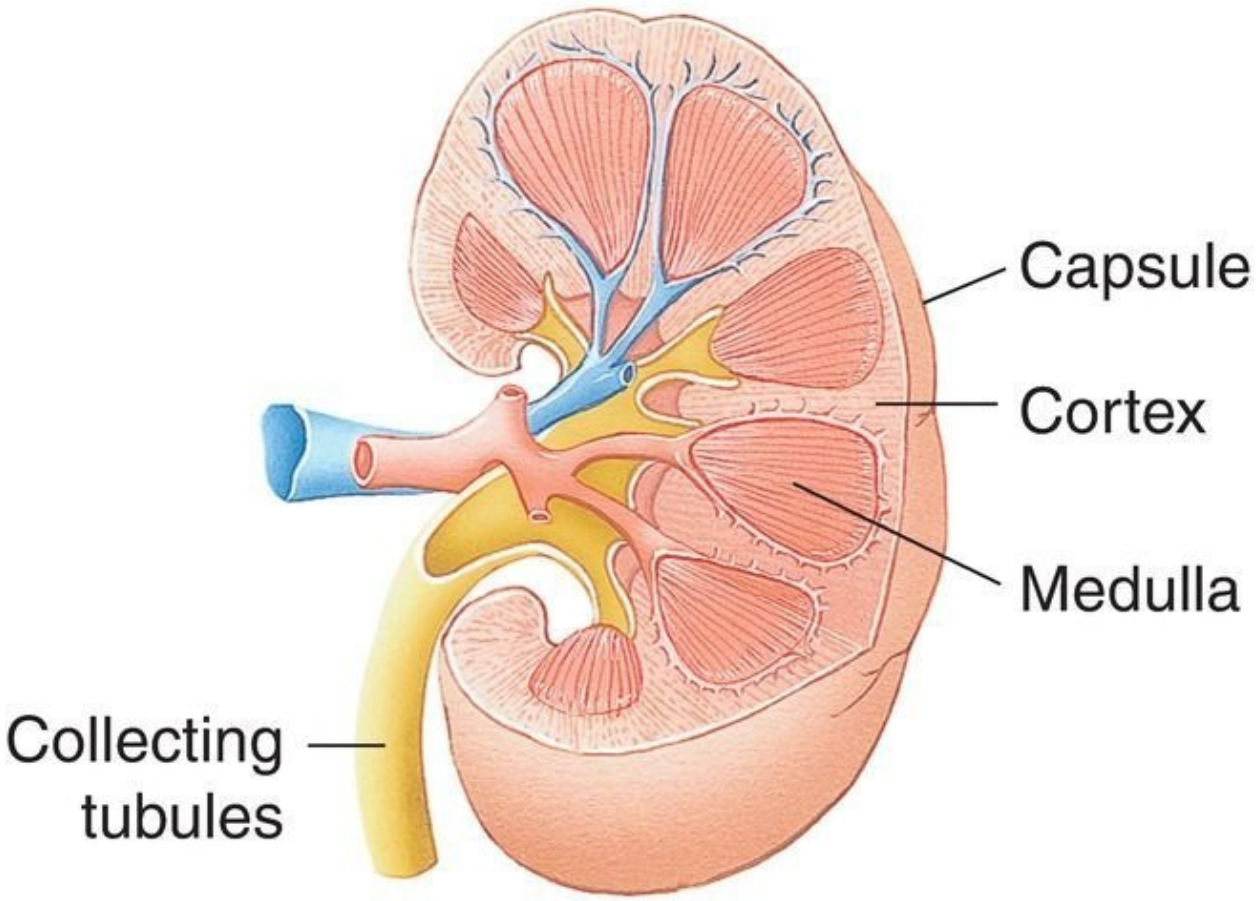

Kidney

KEY

AA	afferent arteriole	**CT**	collecting tubule	**M**	medulla
AT	ascending thick limb of Henle's loop	**CV**	capsular vessel	**MD**	macula densa
AV	arcuate vessel	**DT**	distal convoluted tubule	**MR**	medullary ray
BS	Bowman's space	**EA**	efferent arteriole	**PR**	pars recta
C	cortex	**Fb**	fibroblast	**PT**	proximal convoluted tubule
Ca	capsule	**G**	glomerulus	**RC**	renal corpuscle
CL	cortical labyrinth	**IA**	interlobular artery		
CN	capillary network	**IV**	interlobular vessel		

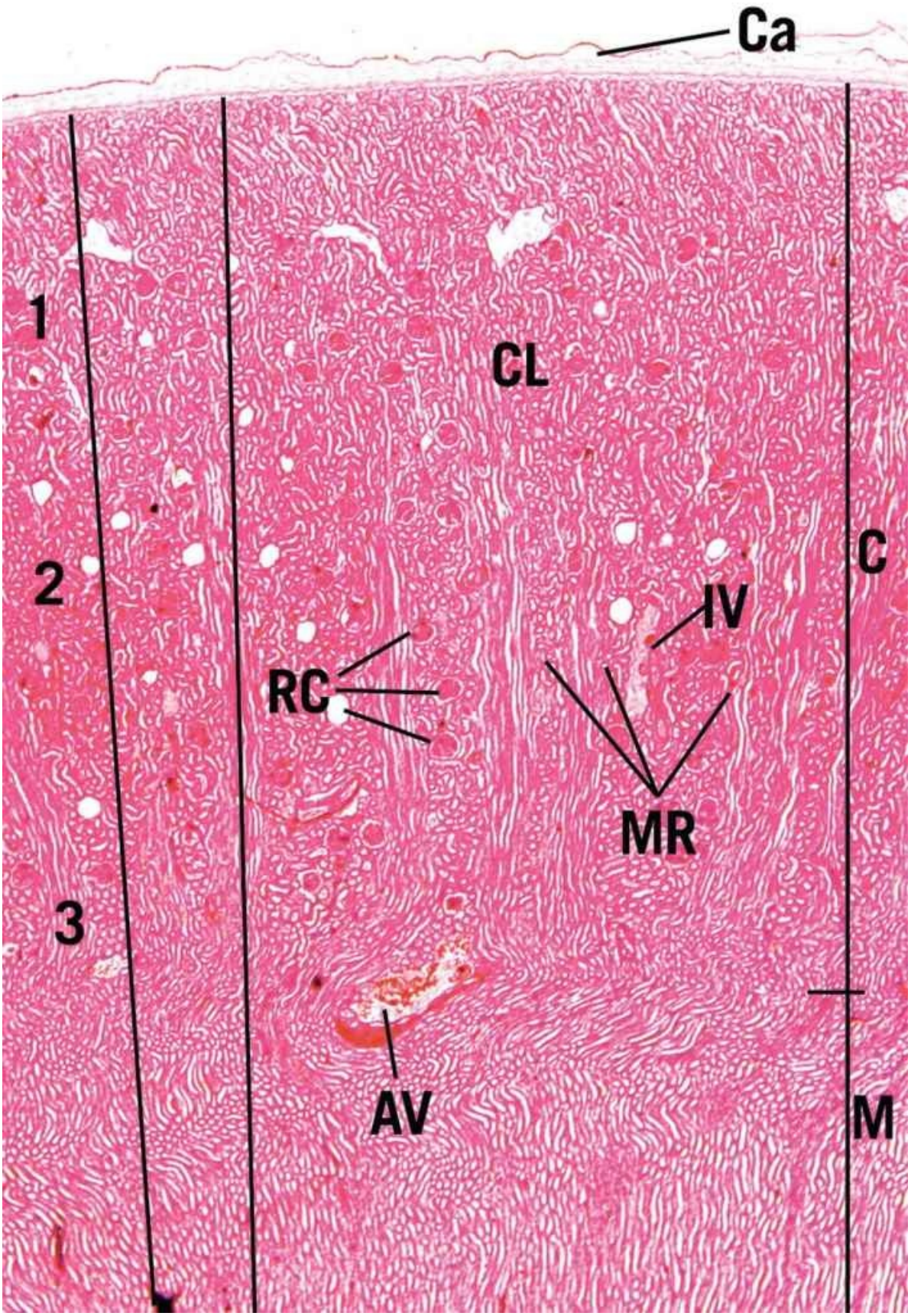
Ca
1
2
3
CL
C
IV
RC
MR
AV
M

FIGURE 1

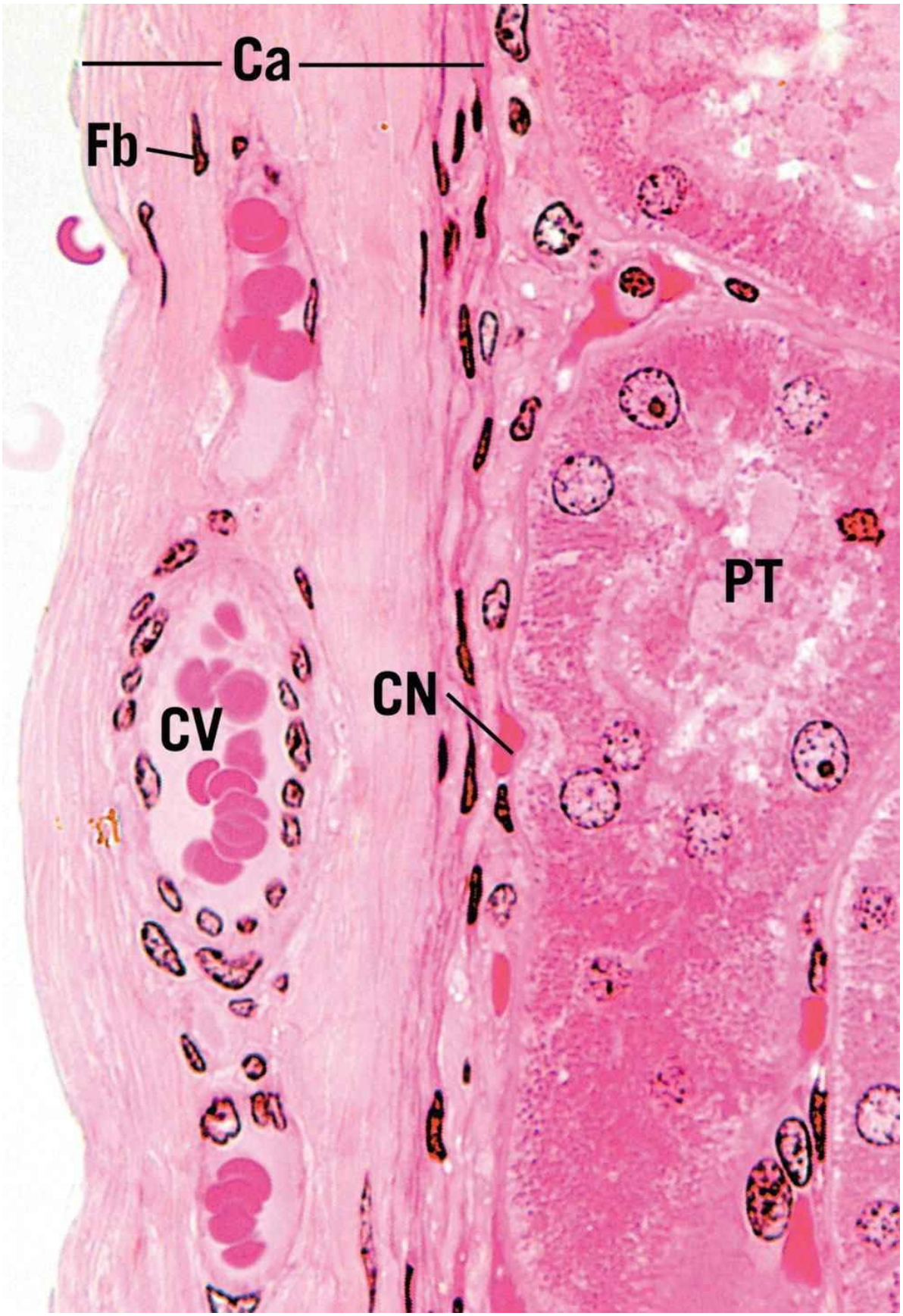
Ca
Fb
PT
CV
CN

FIGURE 2

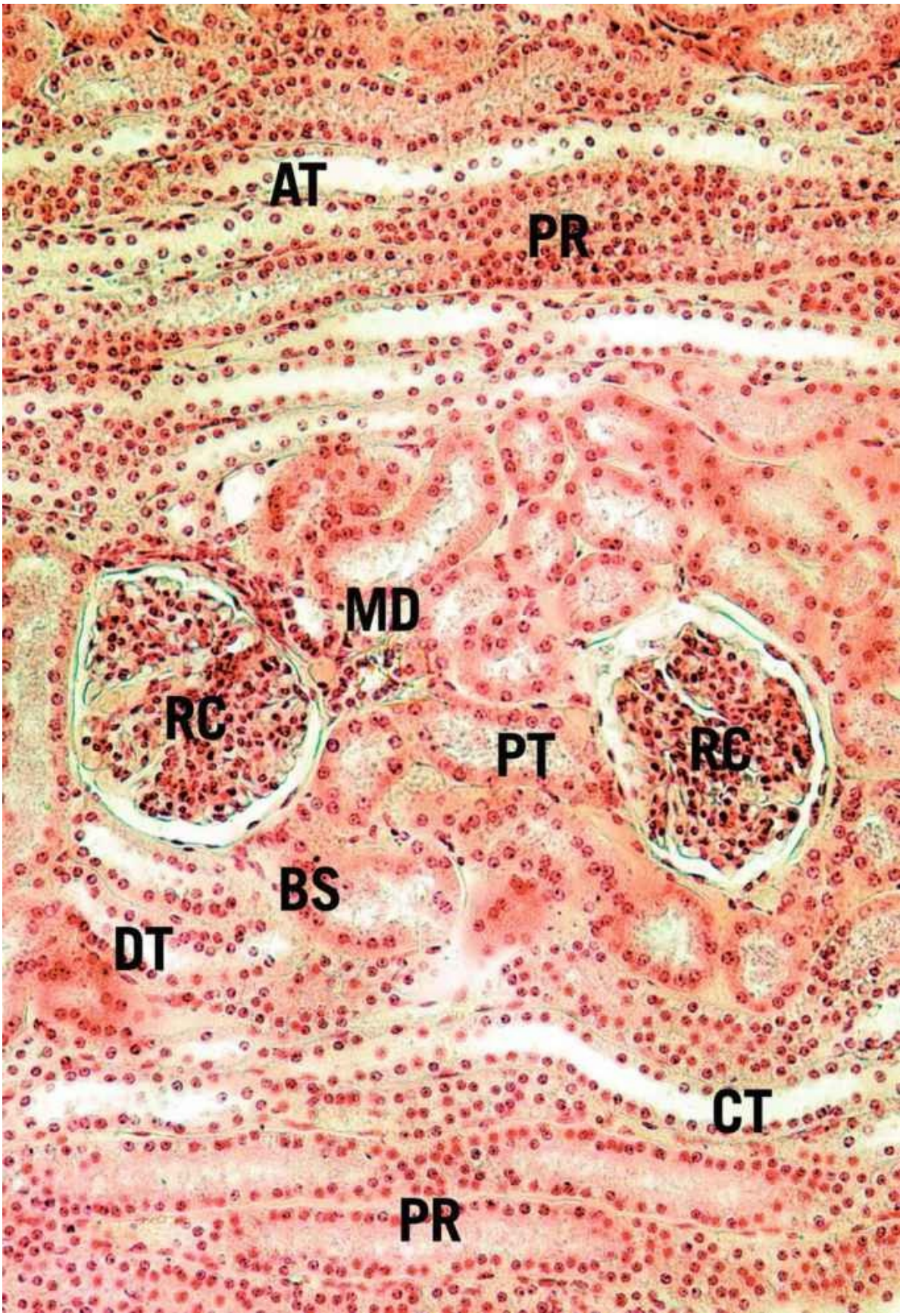
AT
PR
MD
RC
PT
RC
BS
DT
CT
PR

FIGURE 3

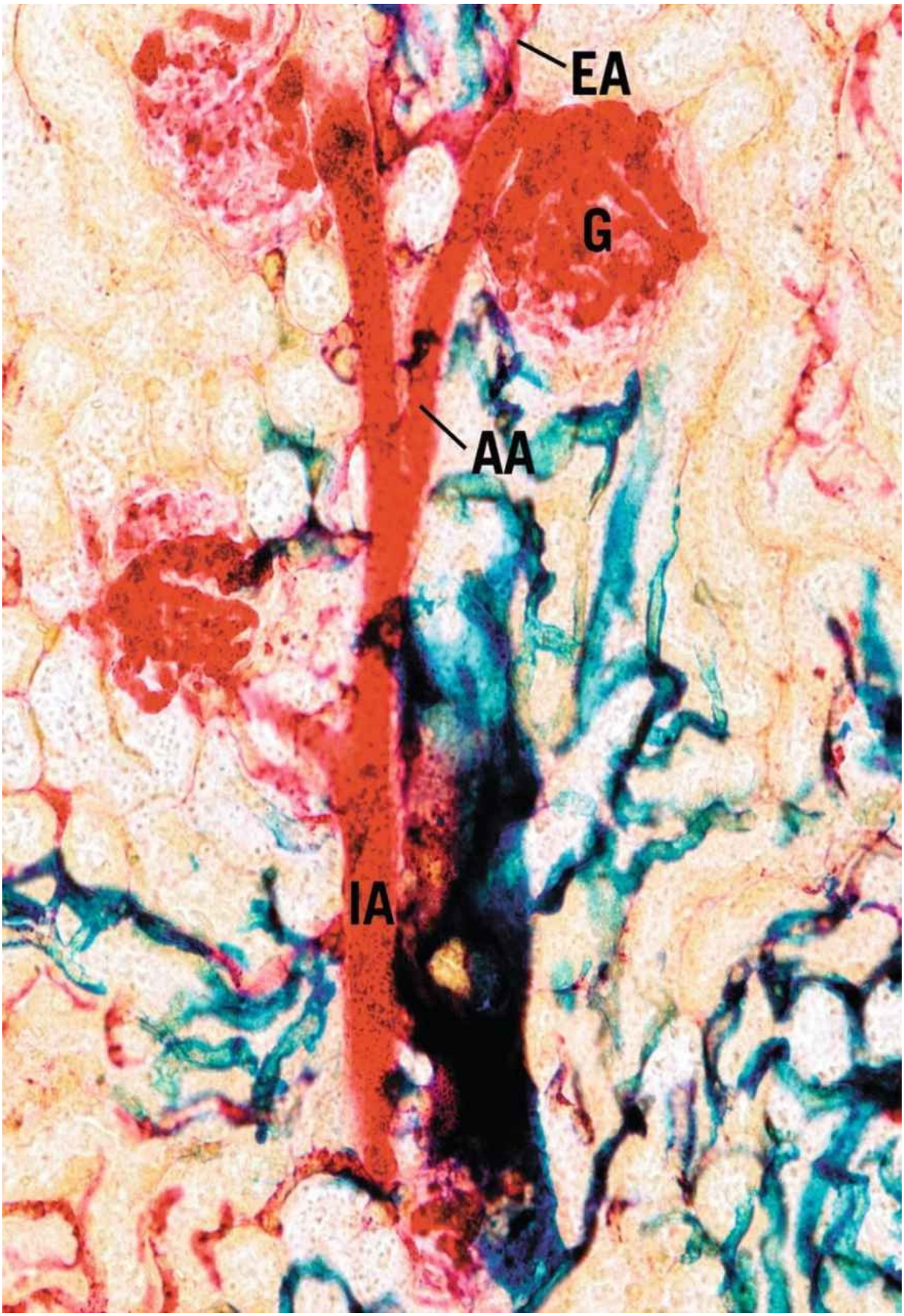
EA
G
AA
IA

FIGURE 4

PLATE 16-2 Renal Cortex

FIGURE 1 Kidney cortical labyrinth. Monkey. Plastic section. ×270.

The center of this photomicrograph is occupied by a renal corpuscle. The urinary pole is evident as the short neck empties into the convoluted portion of the **proximal tubule** (PT). The renal corpuscle is composed of the **glomerulus** (G); tufts of capillaries; the visceral layer of Bowman's capsule (podocytes) that is intimately associated with the glomerulus; **Bowman's space** (BS), into which the ultrafiltrate is expressed from the capillaries; and the **parietal layer** (PL) of Bowman's capsule, consisting of a simple squamous epithelium. Additionally, mesangial cells are also present in the renal corpuscle. Most of the tubular profiles surrounding the renal corpuscle are transverse sections of the darker-staining **proximal tubules** (PT), which outnumber the cross sections of the lighter-staining **distal tubules** (DT).

FIGURE 2 Kidney cortical labyrinth. Monkey. Plastic section. ×270.

The renal corpuscle in the center of the photomicrograph displays all of the characteristics identified in Figure 1, except that instead of the urinary pole, the **vascular pole** (VP) is presented. That is the region where the afferent and efferent glomerular arterioles enter and leave the renal corpuscle, respectively. Some of the smooth muscle cells of the afferent (and sometimes efferent) glomerular arterioles are modified in that they contain renin granules. These modified cells are known as **juxtaglomerular cells** (JC). They are closely associated with the **macula densa** (MD) region of the distal tubule. Again, note that most of the cross-sectional profiles of tubules surrounding the renal corpuscle belong to the convoluted portion of the **proximal tubules** (PT), whereas only one or two are distal tubules. Observe the rich **vascularity** (BV) of the renal cortex as well as the scant amount of connective tissue elements

(*arrows*) associated with these vessels.

FIGURE 3 Kidney cortical labyrinth. Monkey. Plastic section. ×270.

The vascular pole of this renal corpuscle is very clearly represented. It is in this region that the **afferent glomerular arteriole** (AA) enters the renal corpuscle and the **efferent glomerular arteriole** (EA) leaves, draining the glomerulus. Observe that these two vessels and their capillaries are supported by **mesangial cells** (Mg). Note that although the outer diameter of the afferent glomerular arteriole is greater than that of the efferent glomerular arteriole, their luminal diameters are approximately the same. The renal corpuscle is surrounded by cross-sectional profiles of **distal** (DT) and **proximal** (PT) **tubules**. The *boxed area* is presented at a higher magnification in Figure 4. *Inset*. **Glomerulus. Kidney. Monkey. Plastic section.** ×720. The glomerulus is composed of capillaries whose **endothelial cell** (En) nuclei bulge into the lumen. The endothelial cells are separated from **podocytes** (P), modified visceral cell layer of Bowman's capsule, by a thick basal lamina (*arrows*). **Mesangial cells** (Mg) form both supporting and phagocytic elements of the renal corpuscle. Note that major processes (*asterisks*) of the podocytes are also distinguishable in this photomicrograph.

FIGURE 4 Juxtaglomerular apparatus. Kidney. Monkey. Plastic section. ×1,325.

The *boxed area* of Figure 3 is magnified to present the juxtaglomerular apparatus. This is composed of the **macula densa** (MD) region of the distal tubule and apparent **juxtaglomerular cells** (JC), modified smooth muscle cells of the **afferent glomerular arteriole** (AA). Observe the granules (*arrowheads*) in the juxtaglomerular cells, which are believed to be the enzyme renin. Note the nuclei (*asterisks*) of the endothelial cells lining the afferent glomerular arteriole.

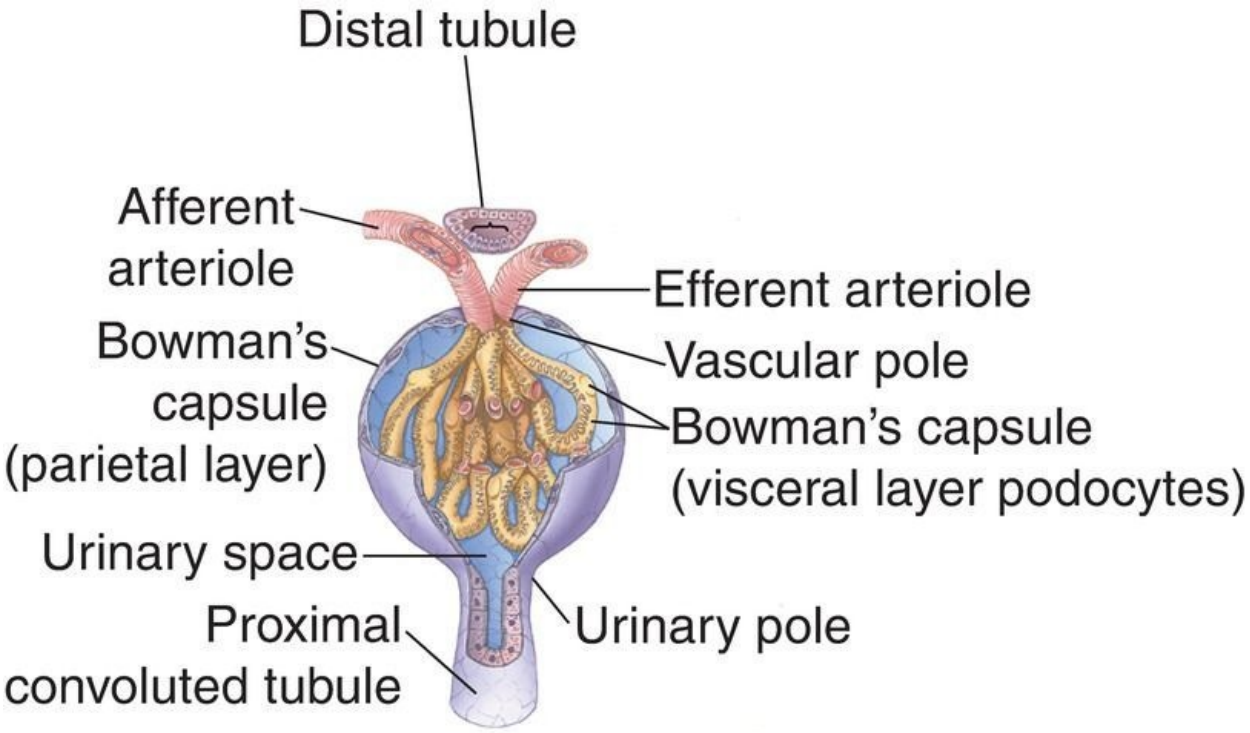

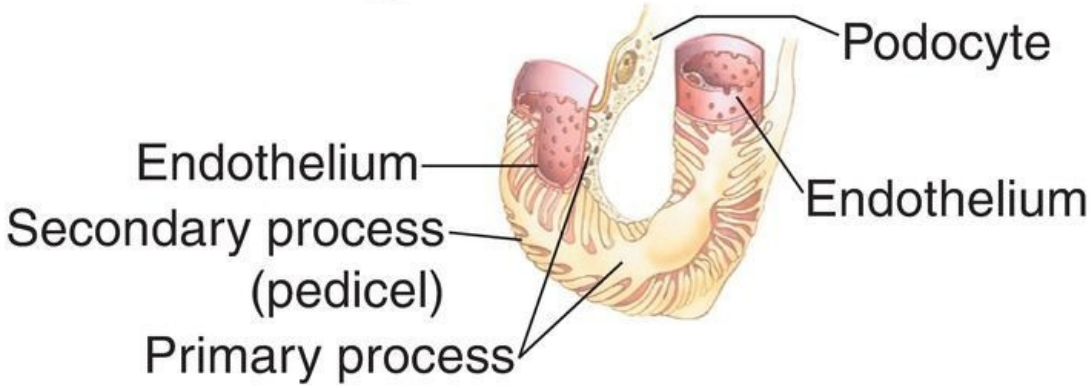

Renal corpuscle

KEY

AA	afferent arteriole	**En**	endothelial cell	**P**	podocyte
BS	Bowman's space	**G**	glomerulus	**PL**	parietal layer
BV	blood vessel	**JC**	juxtaglomerular cell	**PT**	proximal tubule
DT	distal tubule	**MD**	macula densa	**VP**	vascular pole
EA	efferent arteriole	**Mg**	mesangial cell		

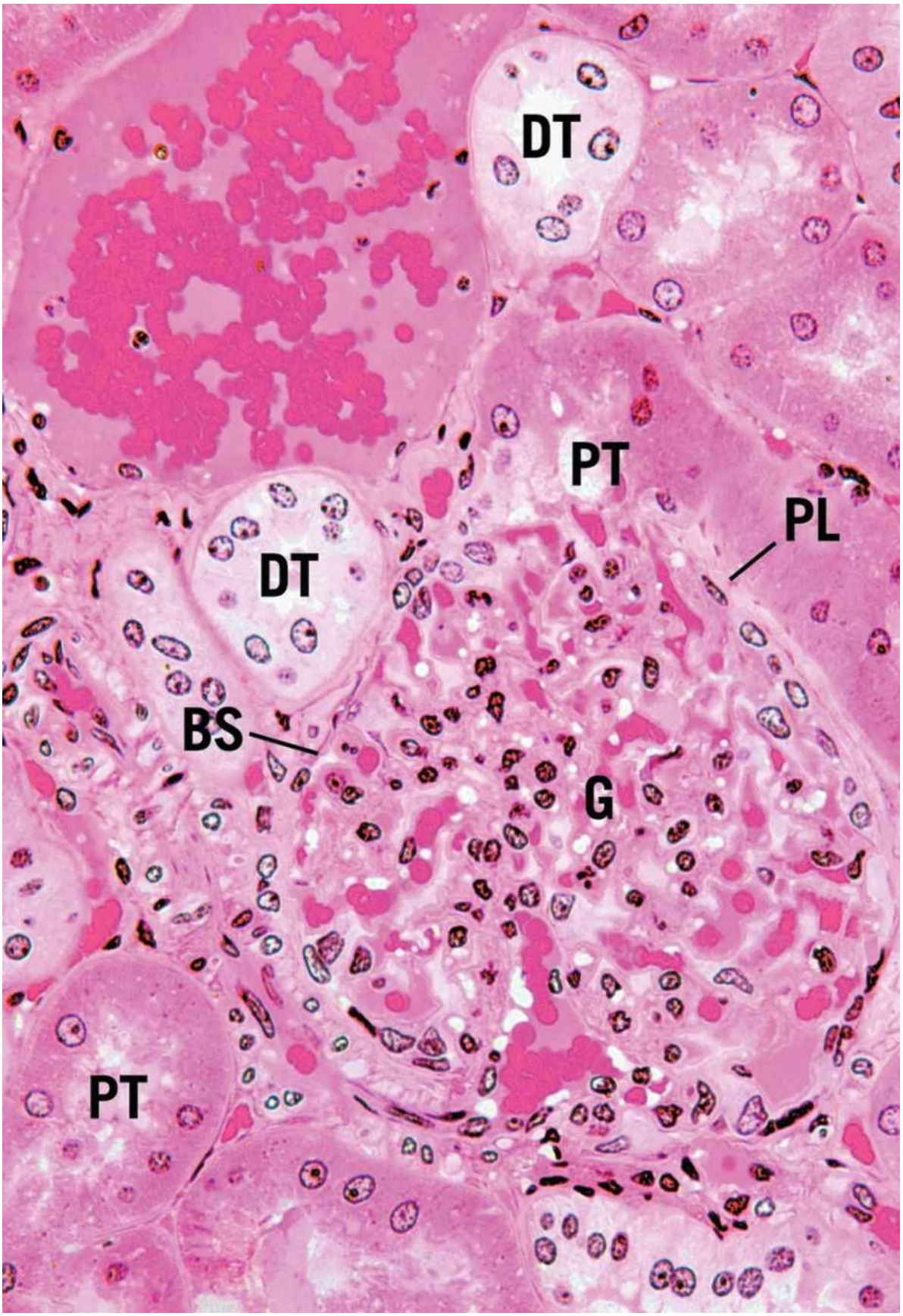
DT
PT
PL
DT
BS
G
PT

FIGURE 1

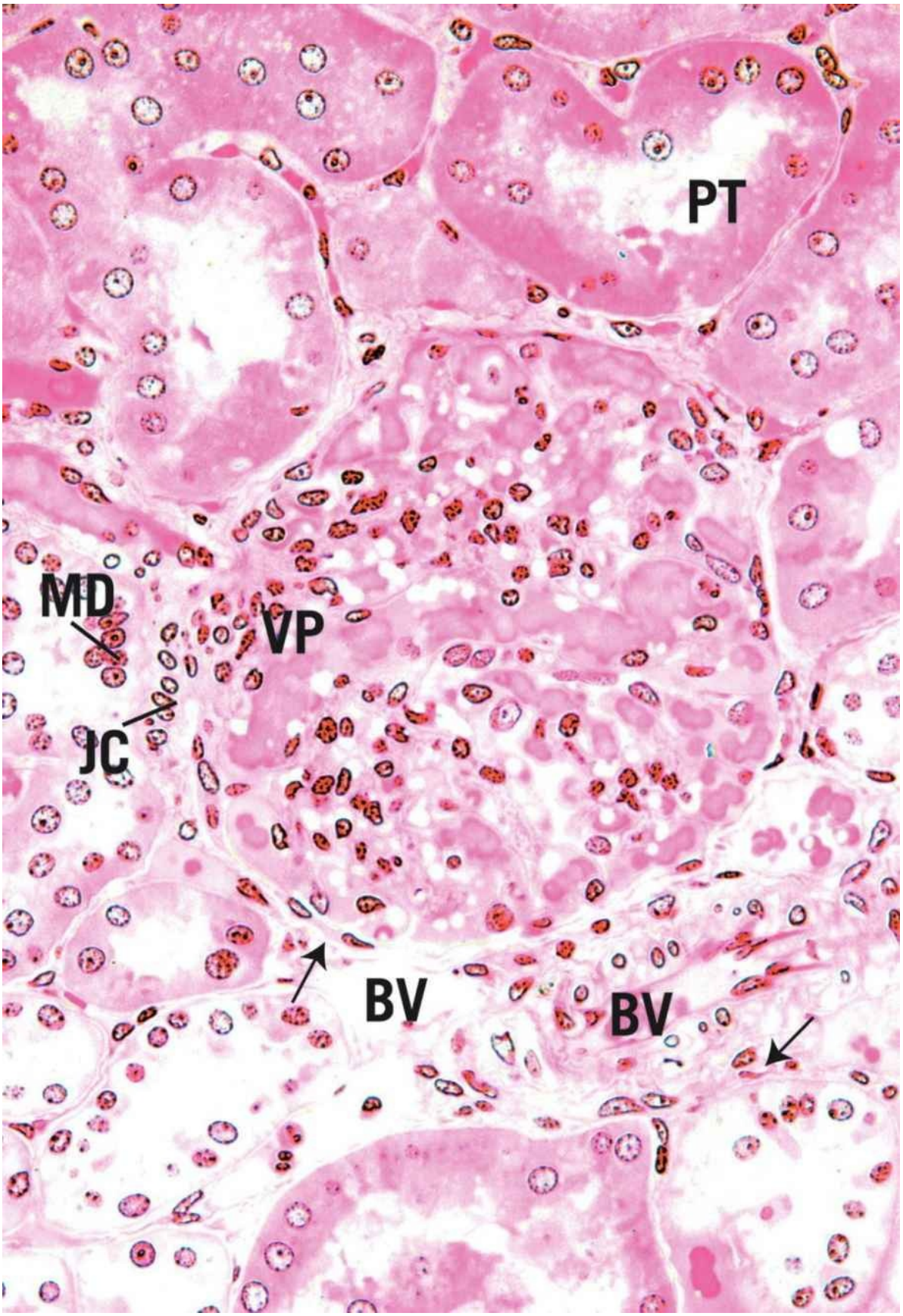
PT
MD
VP
JC
BV
BV

FIGURE 2

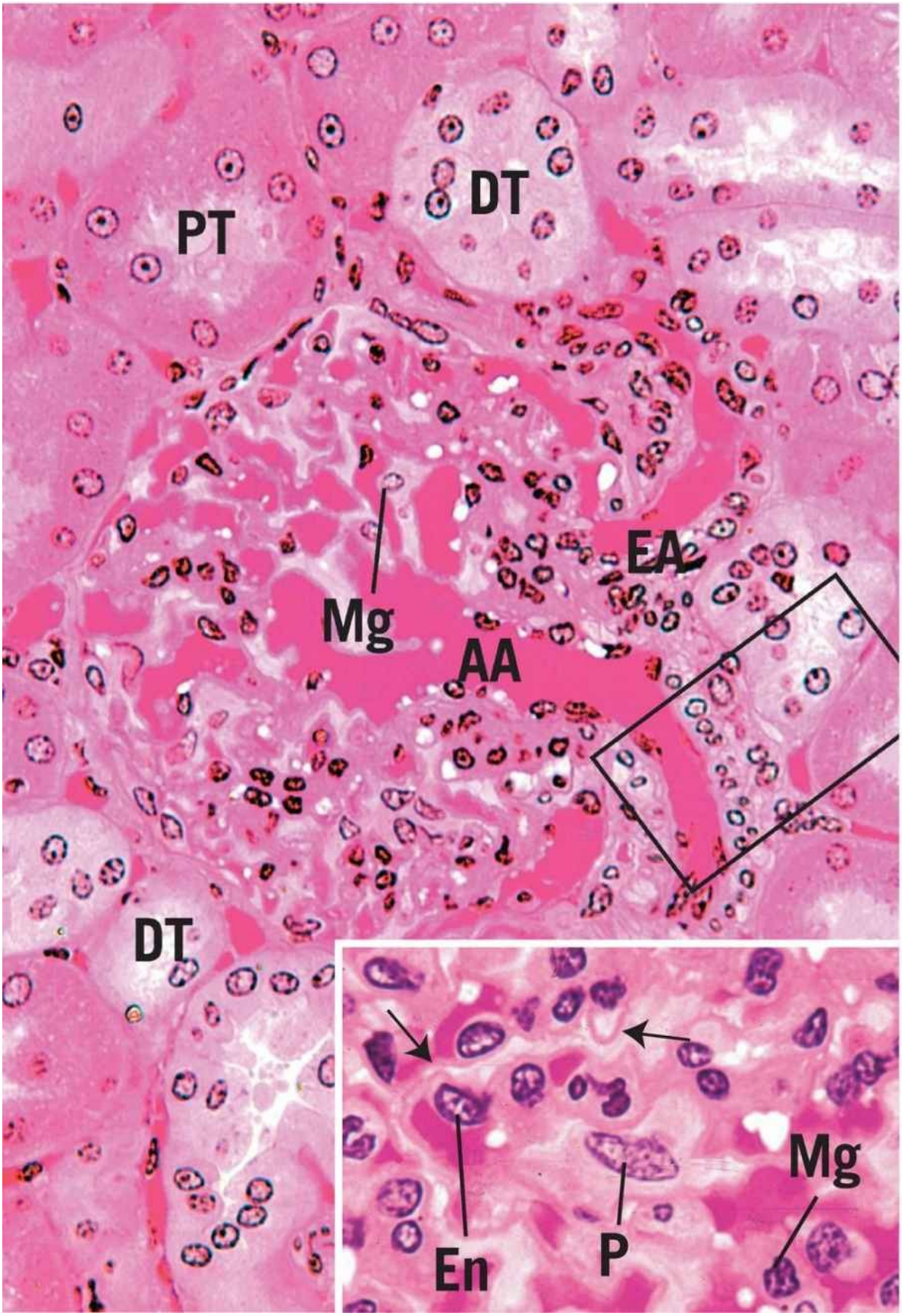
PT
DT
Mg
EA
AA
DT
En
P
Mg

FIGURE 3

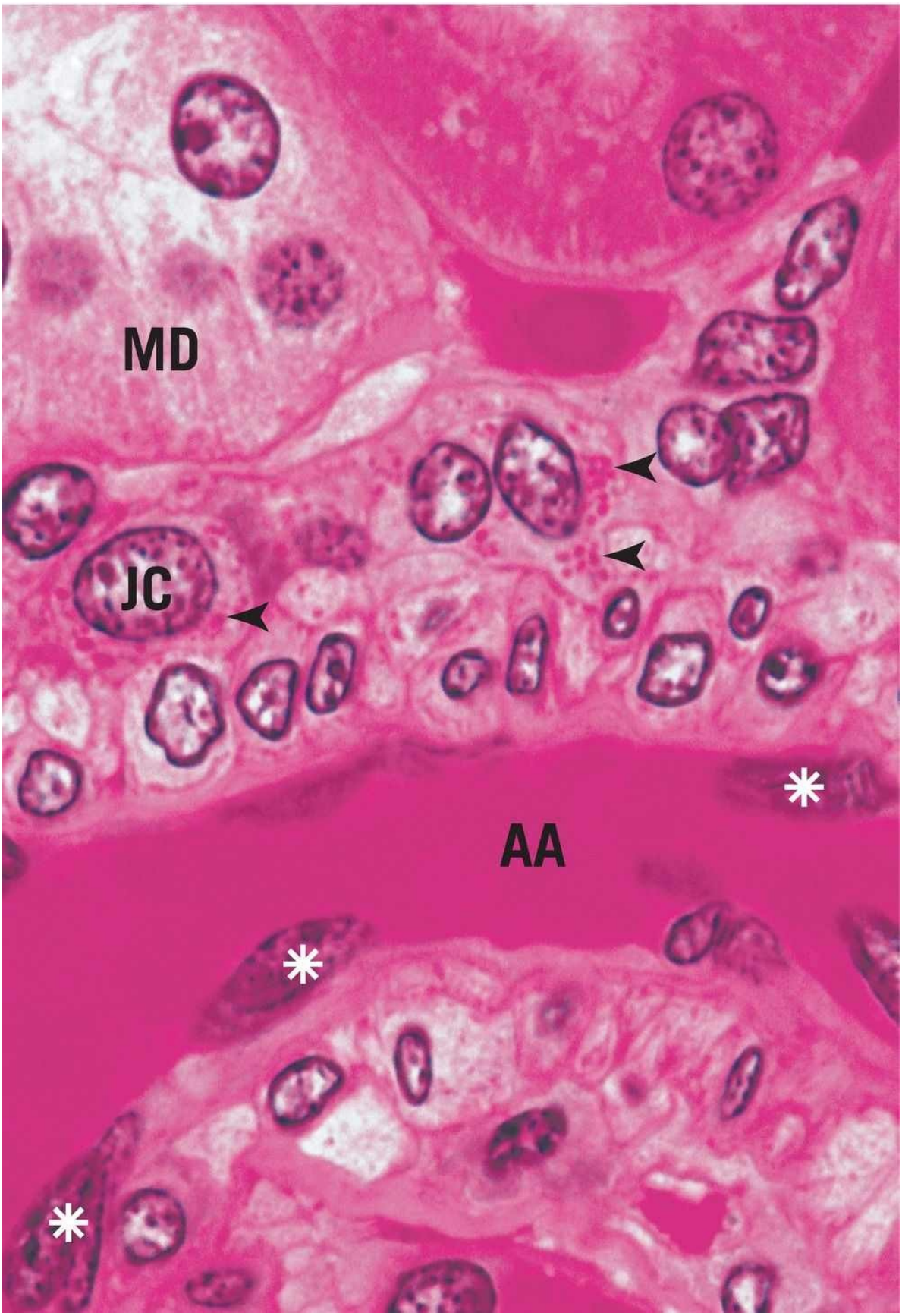
MD
JC
AA

FIGURE 4

PLATE 16-3 Glomerulus, Scanning Electron Microscopy

FIGURE 1

FIGURE 1 Scanning electron micrograph of a glomerulus, displaying the primary and secondary processes and pedicels of podocytes. Top, ×700; bottom, ×4,000; and *inset,* ×6,000. (From Ross MH, Reith EJ, Romrell LJ. Histology: A Text and Atlas, 2nd ed. Baltimore: Williams & Wilkins, 1989:536.)

PLATE 16-4 Renal Corpuscle, Electron Microscopy

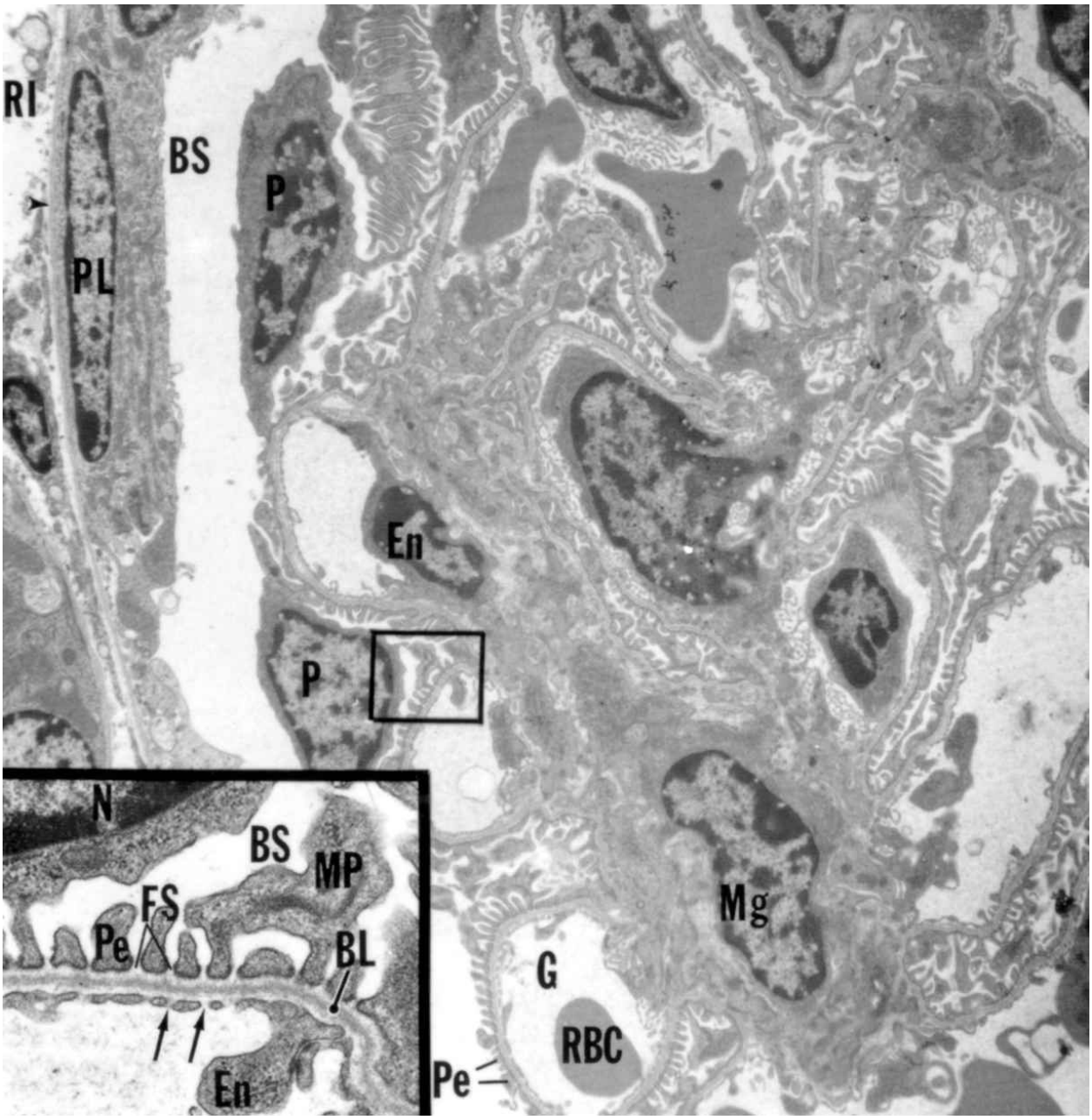

FIGURE 1

FIGURE 1 Kidney cortex. Renal corpuscle. Mouse. Electron microscopy. ×3,780.

Various components of the renal corpuscle are displayed in this electron micrograph. Note the basal lamina (*arrowhead*) separating the simple squamous cells of the **parietal layer** (PL) of Bowman's capsule from the **renal**

interstitium (RI). **Bowman's space** (BS) and the **podocytes** (P) are shown to advantage, as are the **glomeruli** (G) and surrounding **pedicels** (Pe). **Mesangial cells** (Mg) occupy the space between capillary loops, and several **red blood cells** (RBC) and **endothelial cells** (En) are also evident. *Inset*. **Podocyte and glomerulus. Mouse. Electron microscopy.** ×6,300. This is a higher magnification of the *boxed area*, presenting a portion of a podocyte. Observe its **nucleus** (N), **major process** (MP), and **pedicels** (Pe). Note that the pedicels lie on a **basal lamina** (BL) that is composed of a lamina rara externa, lamina densa, and lamina rara interna. Observe the fenestrations (*arrows*) in the **endothelial lining** (En) of the glomerulus. The spaces between the pedicels, known as **filtration slits** (FS), lead into **Bowman's space** (BS).

PLATE 16-5 Renal Medulla

FIGURE 1 Renal medulla. Monkey. Plastic section. ×270.

This photomicrograph of the renal medulla demonstrates the arrangement of the various tubular and vascular structures. The formed connective tissue elements among the tubules and vessels are very sparse and constitute mainly fibroblasts, macrophages, and fibers. The major tubular elements in evidence are the **collecting tubules** (CT), recognizable by the conspicuous lateral plasma membranes of their tall cuboidal (or low columnar) cells, **thick limbs of Henle's loop** (TH), and occasional **thin limbs of Henle's loop** (TL). Many vascular elements are noted; these are the vasa recta spuria, whose thicker-walled descending limbs are the **arteriolae rectae spuriae** (AR) and thinner-walled ascending limbs are the **venulae rectae spuriae** (VR).

FIGURE 2 Renal papilla. x.s. Human. Paraffin section. ×270.

The most conspicuous tubular elements of the renal papilla are the **collecting tubules** (CT), with their cuboidal cells, whose lateral plasma membranes are evident. The numerous thin-walled structures are the **thin limbs of Henle's loop** (TL), as well as the **arteriolae rectae spuriae** (AR) and **venulae rectae spuriae** (VR) that may be identified by the presence of blood in their lumina. The formed connective tissue elements may be discerned in the interstitium among the

various tubules of the kidney. An occasional thick limb of Henle's loop (TH) may also be observed.

FIGURE 3 Renal papilla. x.s. Monkey. Plastic section. ×540.

In the deeper aspect of the medulla, collecting tubules merge with each other, forming larger and larger structures. The largest of these ducts are known as **papillary ducts** (PD), or ducts of Bellini, which may be recognized by their tall, pale columnar cells and their easily discernible lateral plasma membranes (*arrows*). These ducts open at the apex of the renal papilla, in the region known as the area cribrosa. The **thin limbs of Henle's loop** (TL) are evident. These structures form the hairpin-like loops of Henle in this region, where the ascending thin limbs recur to ascend in the medulla, eventually to become thicker, forming the straight portion of the distal tubule. Note that the **arteriolae rectae spuriae** (AR) and the **venulae rectae spuriae** (VR) follow the thin limbs of Henle's loop deep into the renal papilla. Some of the connective tissue elements are marked by *asterisks*.

FIGURE 4 Renal medulla. l.s. Monkey. Plastic section. ×270.

This photomicrograph is similar to Figure 1, except that it is a longitudinal rather than a transverse section of the renal medulla. The center is occupied by a **collecting tubule** (CT), as is distinguished by the tall cuboidal cells whose lateral plasma membranes are evident. The collecting tubule is flanked by **thick limbs of Henle's loop** (TH). The vasa recta are filled with blood, and the thickness of their walls identifies whether they are **arteriolae rectae spuriae** (AR) or **venulae rectae spuriae** (VR). A **thin limb of Henle's loop** (TL) is also identifiable.

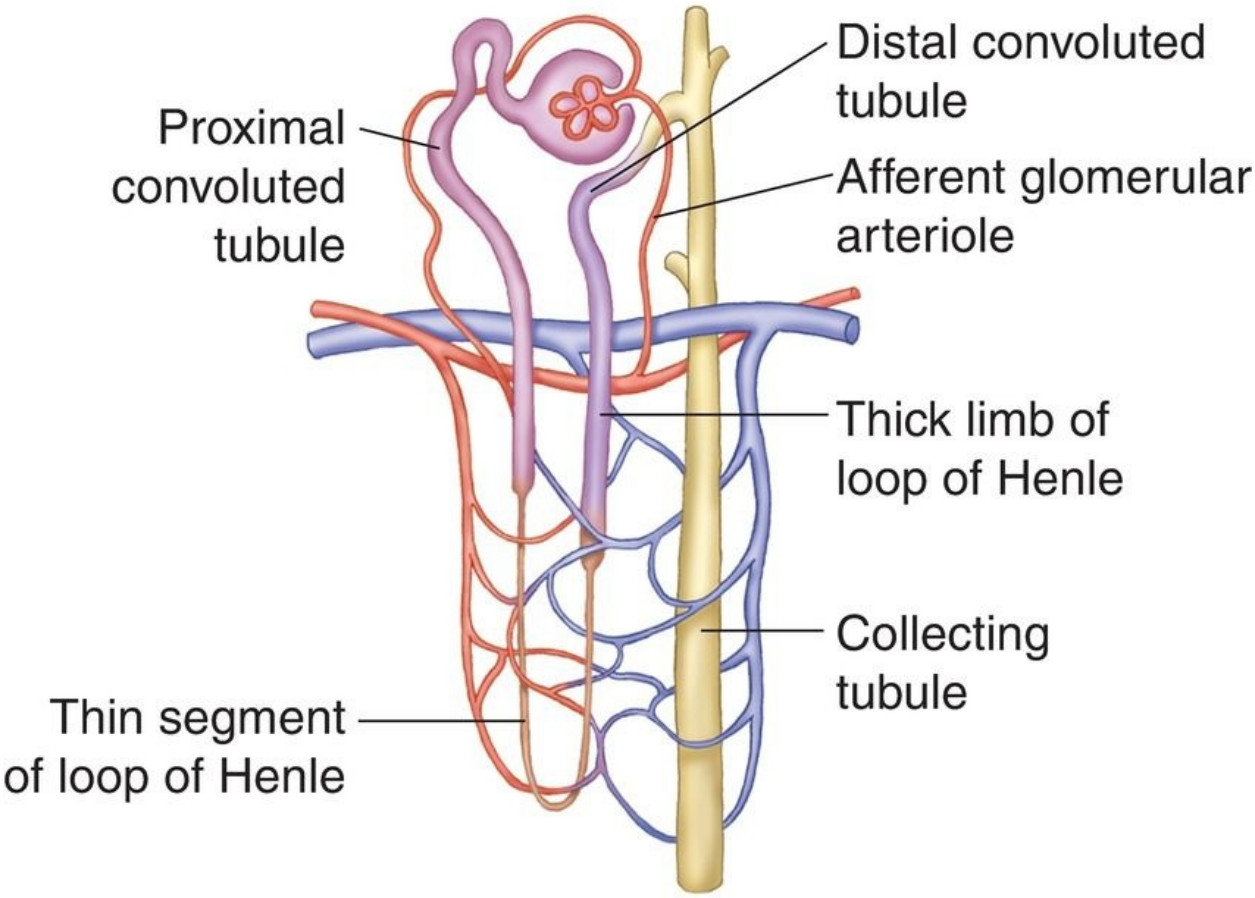

Uriniferous tubule

KEY					
AR	arteriolae rectae spuriae	**TH**	thick limb of Henle's loop	**VR**	venulae rectae spuriae
CT	collecting tubule	**TL**	thin limb of Henle's loop		
PD	papillary duct				

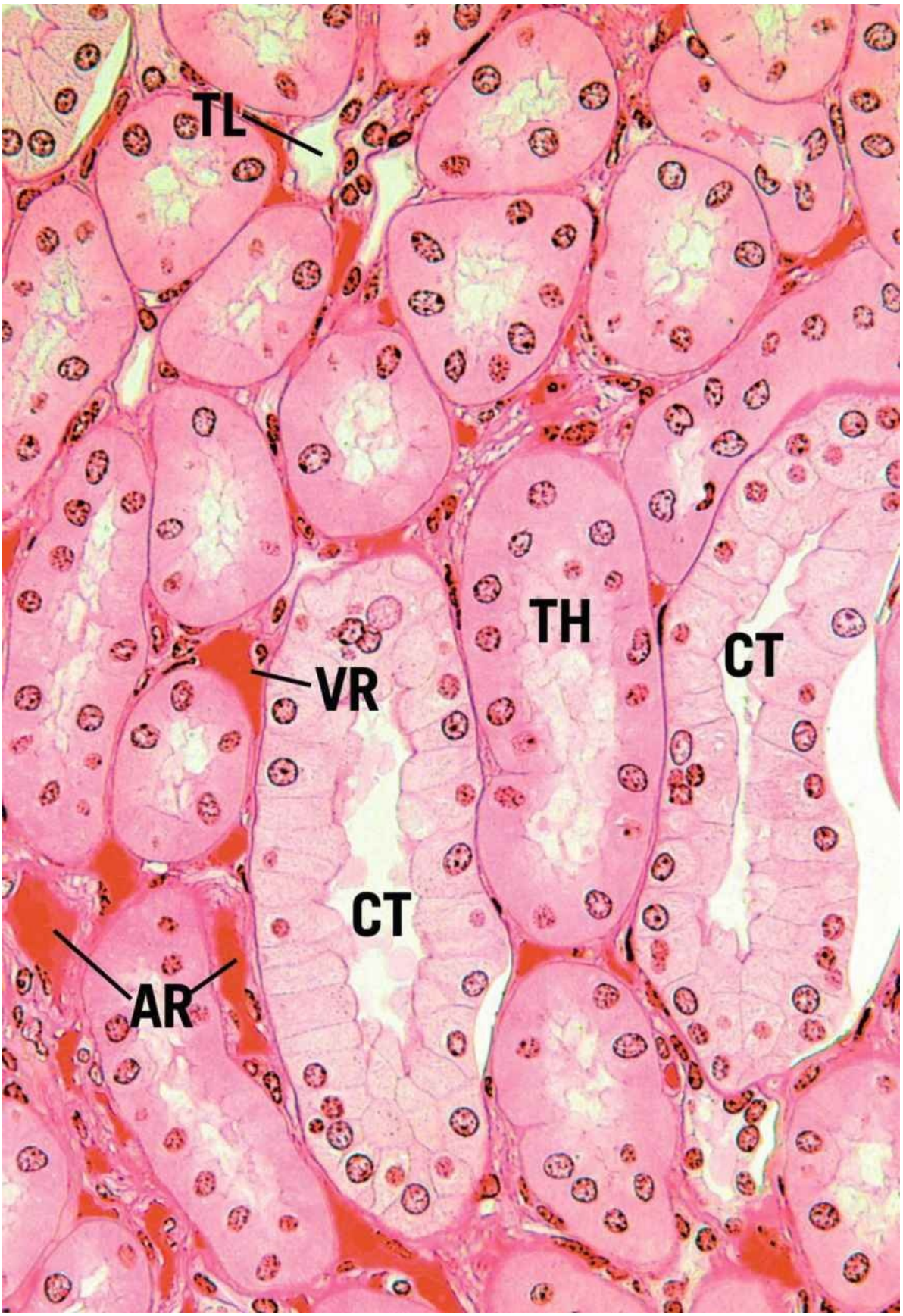
TL
TH
CT
VR
CT
AR

FIGURE 1

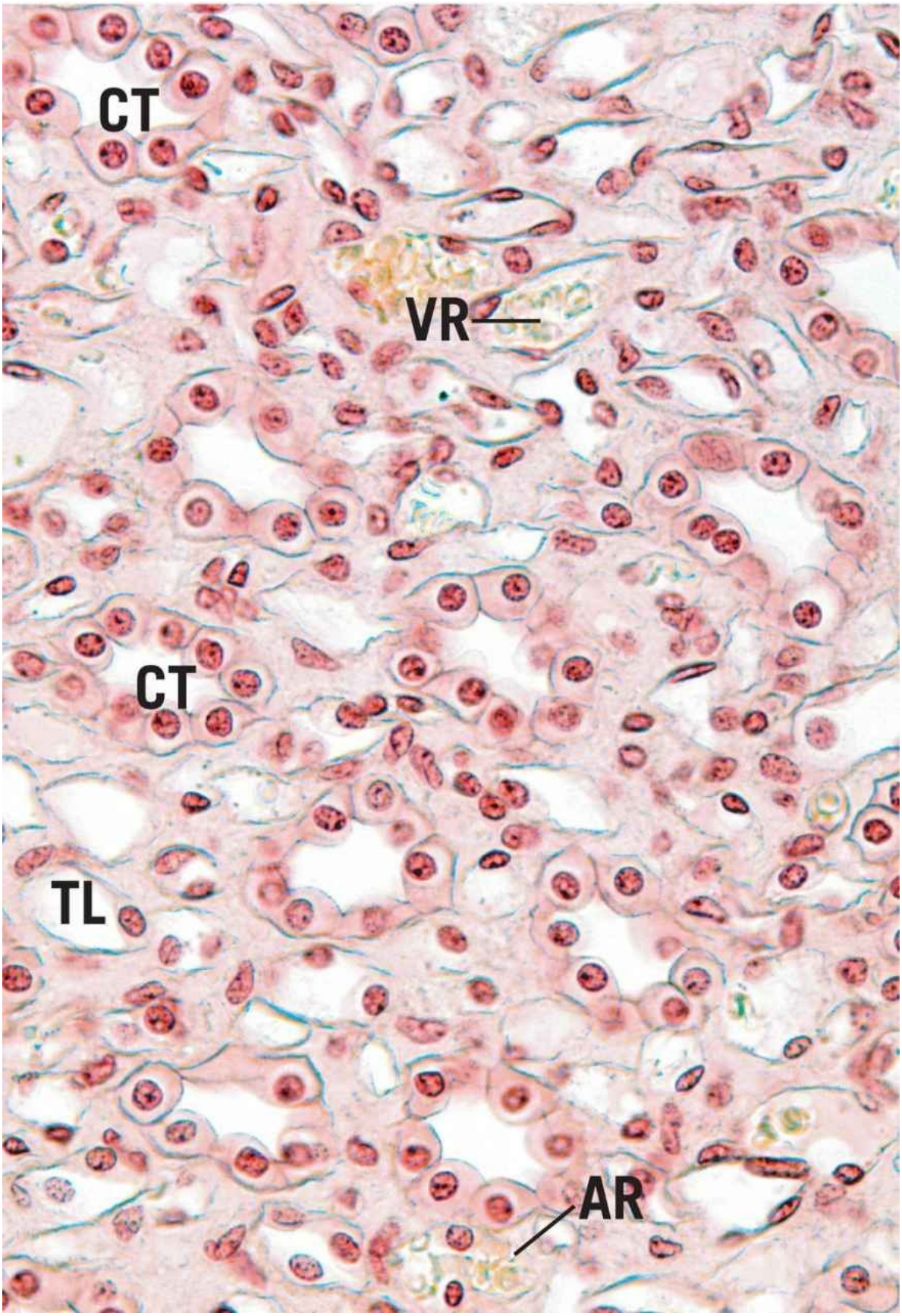
CT
VR
CT
TL
AR

FIGURE 2

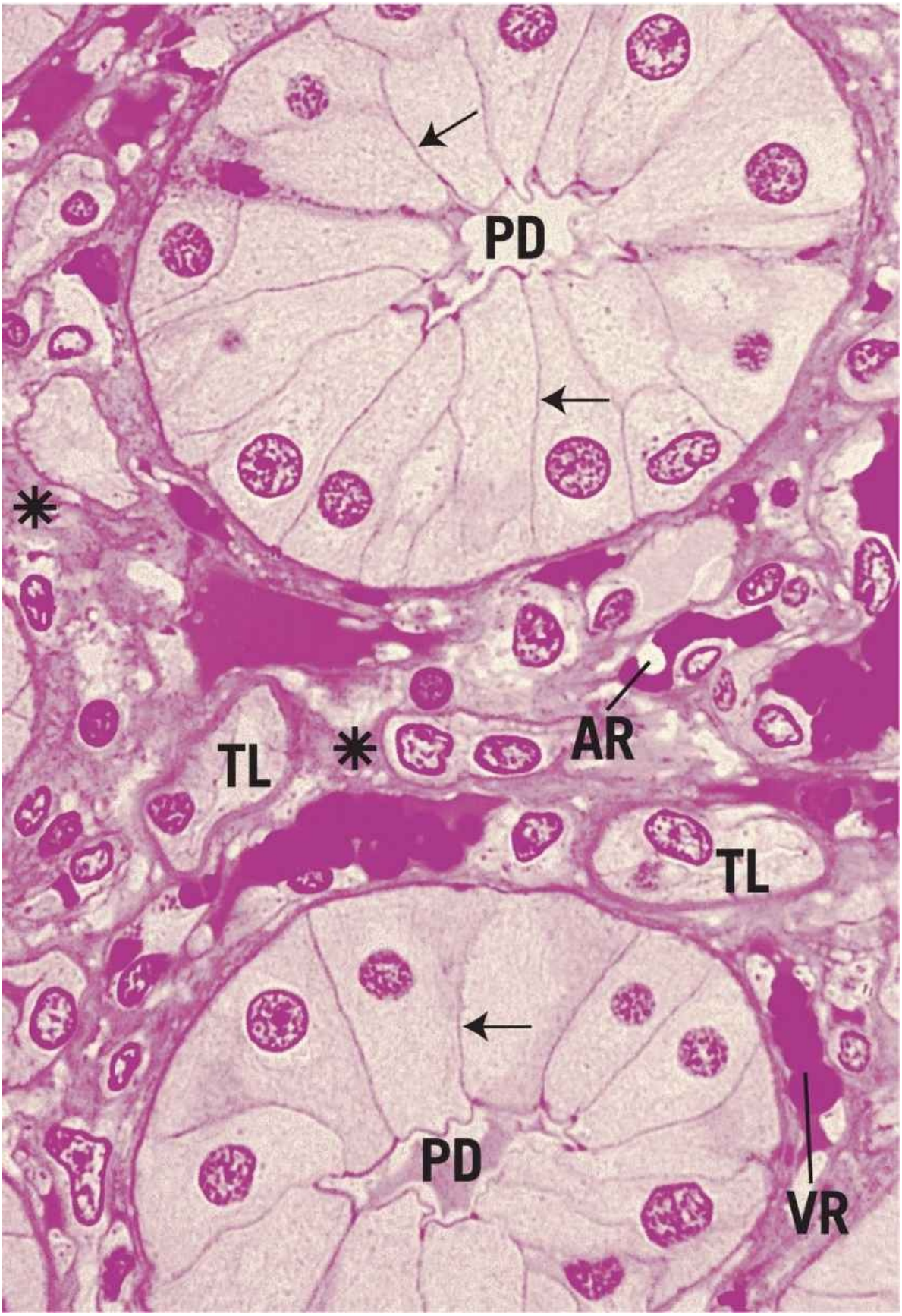
PD
AR
TL
TL
PD
VR

FIGURE 3

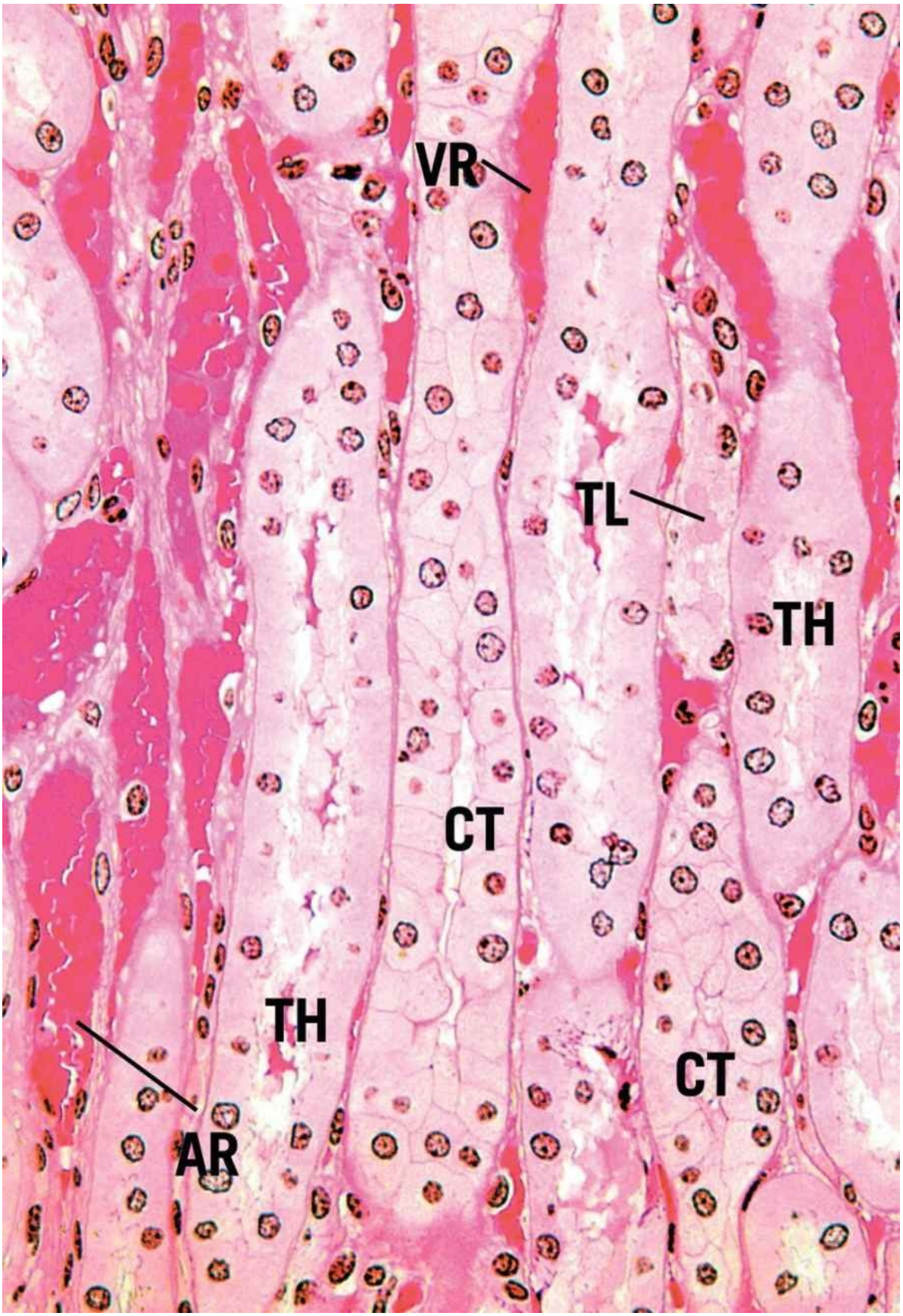
VR
TL
TH
CT
TH
CT
AR

FIGURE 4

PLATE 16-6 Ureter and Urinary Bladder

FIGURE 1 Ureter. x.s. Human. Paraffin section. ×14.

This low-power photomicrograph of the ureter displays its stellate-shaped **lumen** (L) and thick lining **epithelium** (E). The interface between the **subepithelial connective tissue** (SCT) and the **smooth muscle coat** (SM) is indicated by *arrows*. The muscle coat is surrounded by a fibrous **adventitia** (Ad), which houses the numerous vascular channels and nerve fibers that travel with the ureter. Thus, the wall of the ureter consists of the mucosa (epithelium and underlying connective tissue), muscularis, and adventitia.

FIGURE 2 Ureter. x.s. Monkey. Plastic section. ×132.

The mucosa is highly convoluted and consists of a thick, transitional epithelium whose free surface possesses characteristic **dome-shaped cells** (D). The basal cell layer sits on a basal lamina (*arrows*), which separates the epithelium from the underlying fibrous connective tissue. The **muscularis** consists of three layers of smooth muscle: **inner longitudinal** (IL), **middle circular** (MC), and **outer longitudinal** (OL). These three layers are not always present, for the outer longitudinal layer is found only in the inferior one-third of the ureter, that is, the portion nearest the urinary bladder. The **adventitia** (Ad) is composed of fibrous connective tissue that anchors the ureter to the posterior body wall and adjacent structures.

FIGURE 3 Urinary bladder. Monkey. Plastic section. ×14.

The urinary bladder stores urine until it is ready to be voided. Since the volume of the bladder changes with the amount of urine it contains, its mucosa may or may not display folds. This particular specimen is not distended, hence the numerous folds (*arrows*). Moreover, the **transitional epithelium** (TE) of this

preparation is also thick, whereas in the distended phase, the epithelium would be much thinner. Note also that the thick **muscularis** is composed of three layers of smooth muscle: **inner longitudinal** (IL), **middle circular** (MC), and **outer longitudinal** (OL). The muscle layers are surrounded either by an adventitia composed of loose connective tissue—as is the case in this photomicrograph—or by a serosa, depending on the region of the bladder being examined.

FIGURE 4 Urinary bladder. Monkey. Plastic section. ×132.

The bladder is lined by **transitional epithelium** (TE), whose typical surface dome-shaped cells are shown to advantage. Some of these cells are binucleated. The epithelium is separated from the underlying connective tissue by a basal lamina (*arrows*). This subepithelial connective tissue is frequently said to be divided into a **lamina propria** (LP) and a **submucosa** (Sm). The vascularity of this region is demonstrated by the numerous **venules** (V) and **arterioles** (A). These vessels possess smaller tributaries and branches that supply the regions closer to the epithelium. *Inset*. **Transitional epithelium. Monkey. Plastic section.** ×540. The *boxed region* of the transitional epithelium is presented at a higher magnification to demonstrate the large, dome-shaped cells (*arrow*) at the free surface. These cells are characteristic of the empty bladder. When that structure is distended with urine, the dome-shaped cells assume a flattened morphology and the entire epithelium becomes thinner (being reduced from 5 to 7 to only 3 cell layers thick). Note that occasional cells may be binucleated.

KEY

A	arteriole	**L**	lumen	**SCT**	subepithelial connective tissue
Ad	adventitia	**LP**	lamina propria	**SM**	smooth muscle coat
D	dome-shaped cell	**MC**	middle circular muscularis	**Sm**	submucosa
E	epithelium	**OL**	outer longitudinal muscularis	**TE**	transitional epithelium
IL	inner longitudinal muscularis			**V**	venule

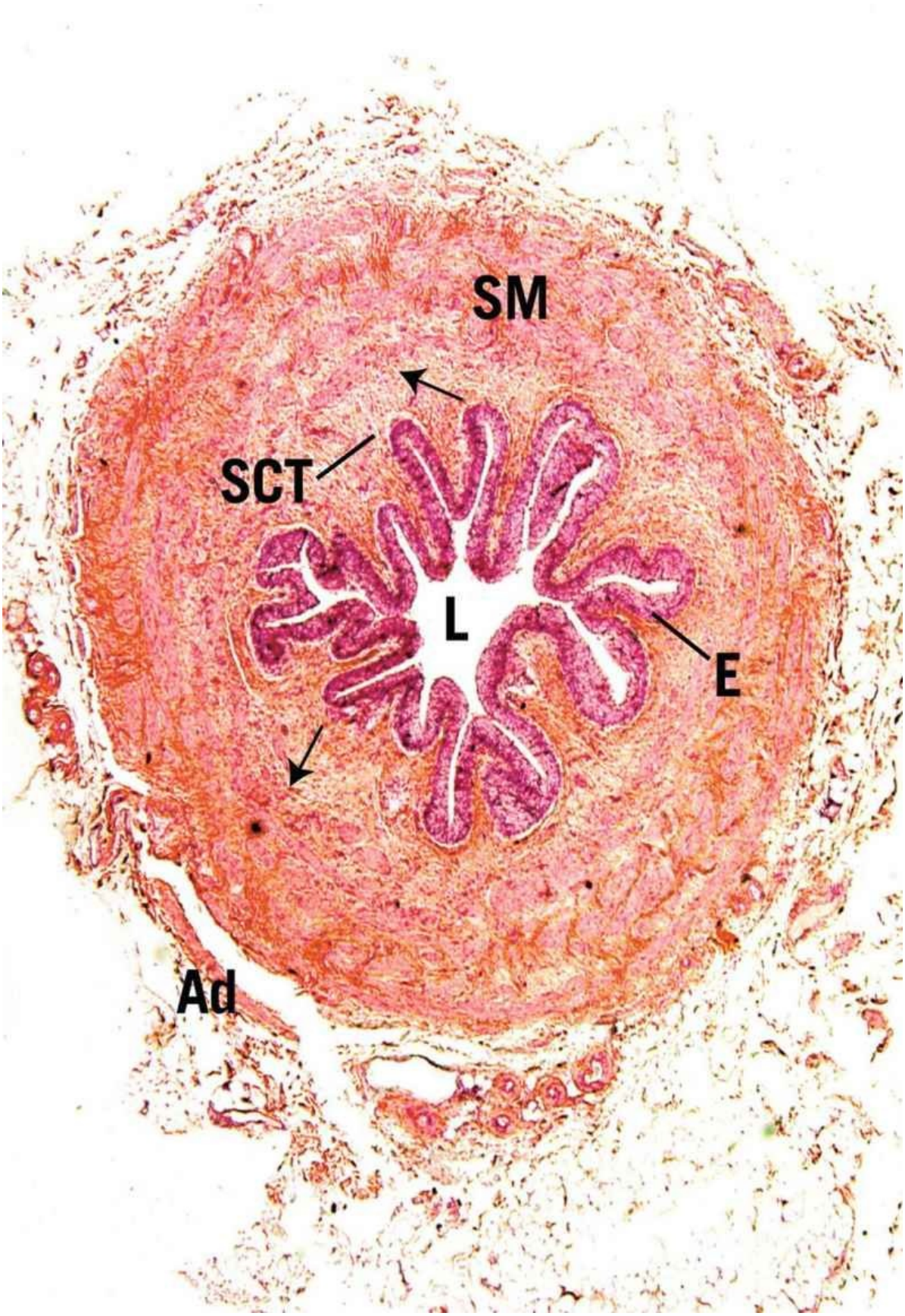
SM
SCT
L
E
Ad

FIGURE 1

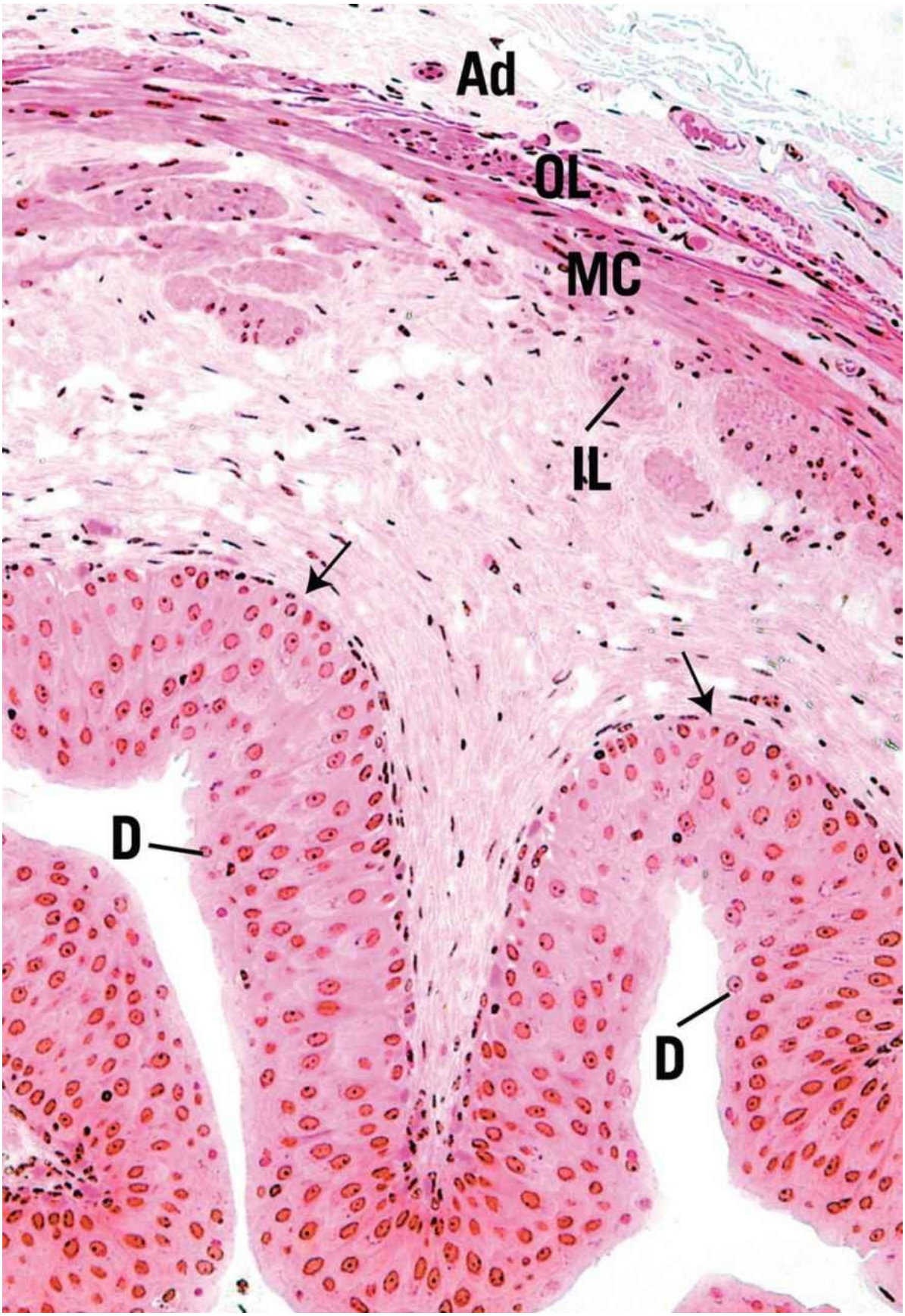
Ad
OL
MC
IL
D
D

FIGURE 2

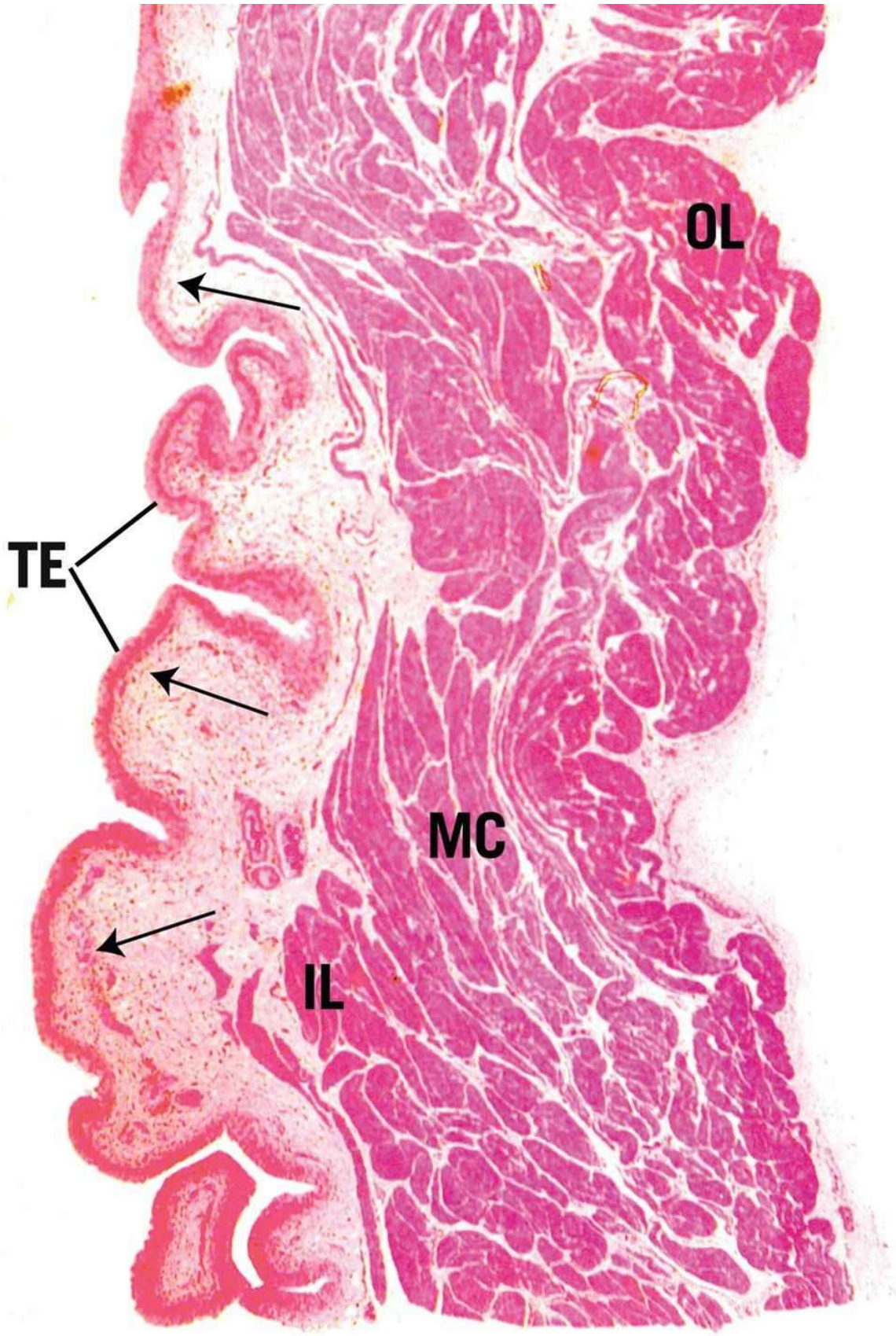
OL
TE
MC
IL

FIGURE 3

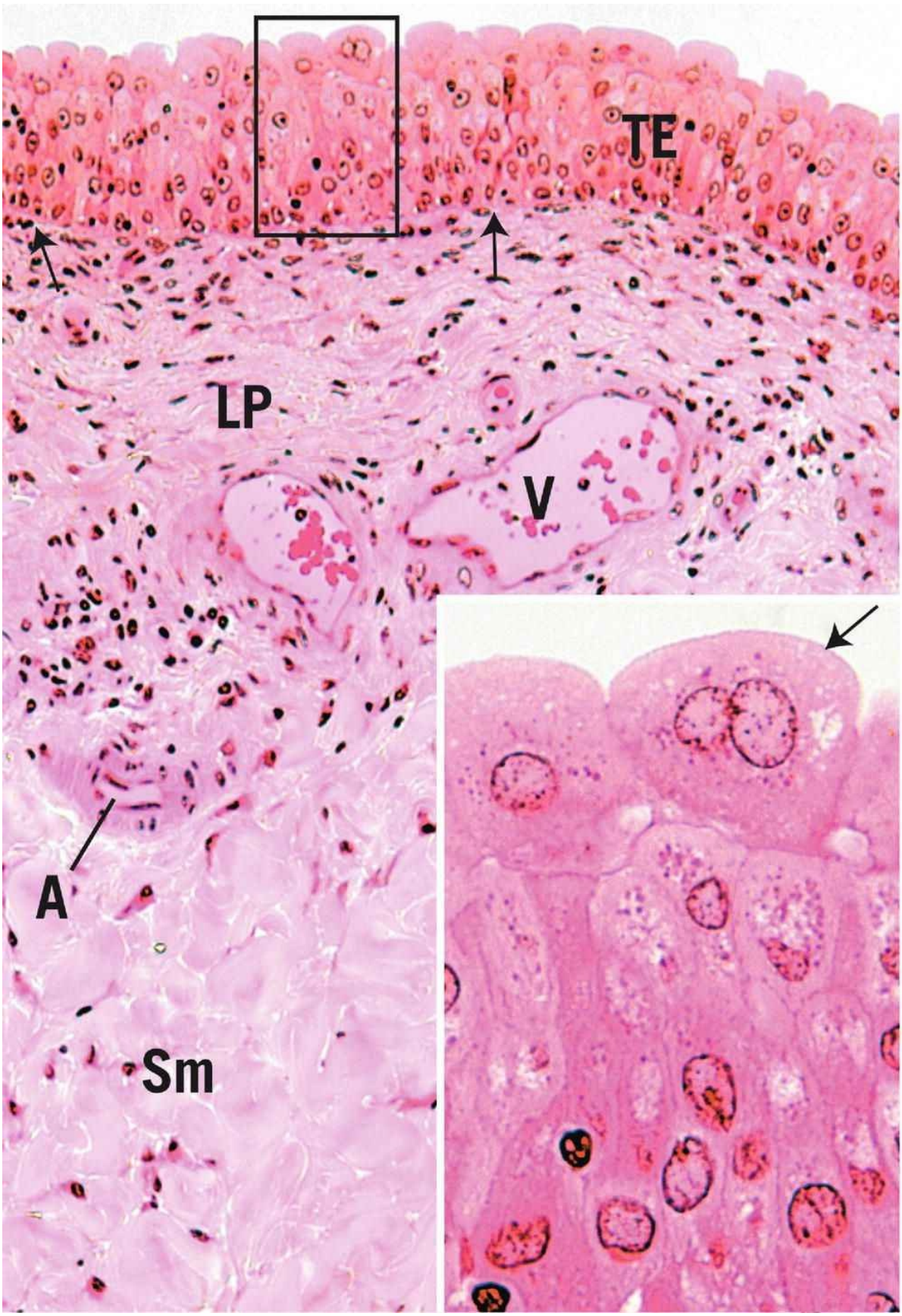
TE
LP
V
A
Sm

FIGURE 4

Selected Review of Histologic Images

REVIEW PLATE 16-1

FIGURE 1 Kidney cortex. Human. Paraffin section. ×270.

Two renal corpuscles and cross sections of their associated **distal convoluted tubules** (DT) and **proximal convoluted tubules** (PT) are clearly evident. Note that the **glomerulus** (G); **Bowman's space** (BS), also known as urinary space, and the **parietal layer** (*arrow*) of Bowman's capsule are also labeled.

FIGURE 2 Kidney cortex. Human. Paraffin section. ×540.

This high-magnification photomicrograph of a renal corpuscle demonstrates that the **afferent glomerular arteriole** (AA) is closely associated with the **macula densa** (MD) of the distal tubule. The **glomerulus** (G) occupies most of the renal corpuscle, whose **parietal layer** (PL), composed of a simple squamous epithelium, encloses **Bowman's space** (BS). One of the cross sections of the **proximal convoluted tubule** (PT) is also labeled.

FIGURE 3 Kidney medulla. Human. Paraffin section. l.s. ×270.

This longitudinal section of the renal medulla displays the **collecting tubules** (CT) to advantage. Their simple cuboidal epithelia possess round centrally placed nuclei and conspicuous lateral cell membranes. The **thin limbs** (Tn) and **thick limbs** (Tk) **of Henle's loop** are recognizable because the cells composing

them are of different thickness. These are also distinguishable from the **vasa recta** (VR) whose lumina contain blood cells.

FIGURE 4 Renal papilla. Human. Paraffin section. ×56.

This low-magnification photomicrograph is of the apex of one of the renal pyramids, a region known as the **renal papilla** (RP). The **ducts of Bellini** (DB) empty their contents into the **minor calyx** (MC) whose **transitional epithelium** (Ep) reflects onto the surface of the renal papilla.

KEY

AA	afferent glomerular arteriole	**Ep**	transitional epithelium	**RP**	renal papilla
BS	Bowman's space	**G**	glomerulus	**Tn**	thin limb of Henle's loop
CT	collecting tubule	**MC**	minor calyx	**Tk**	thick limb of Henle's loop
DB	ducts of Bellini	**MD**	macula densa	**VR**	vasa recta
DT	distal convoluted tubule	**PL**	parietal layer		
		PT	proximal conoluted tubule		

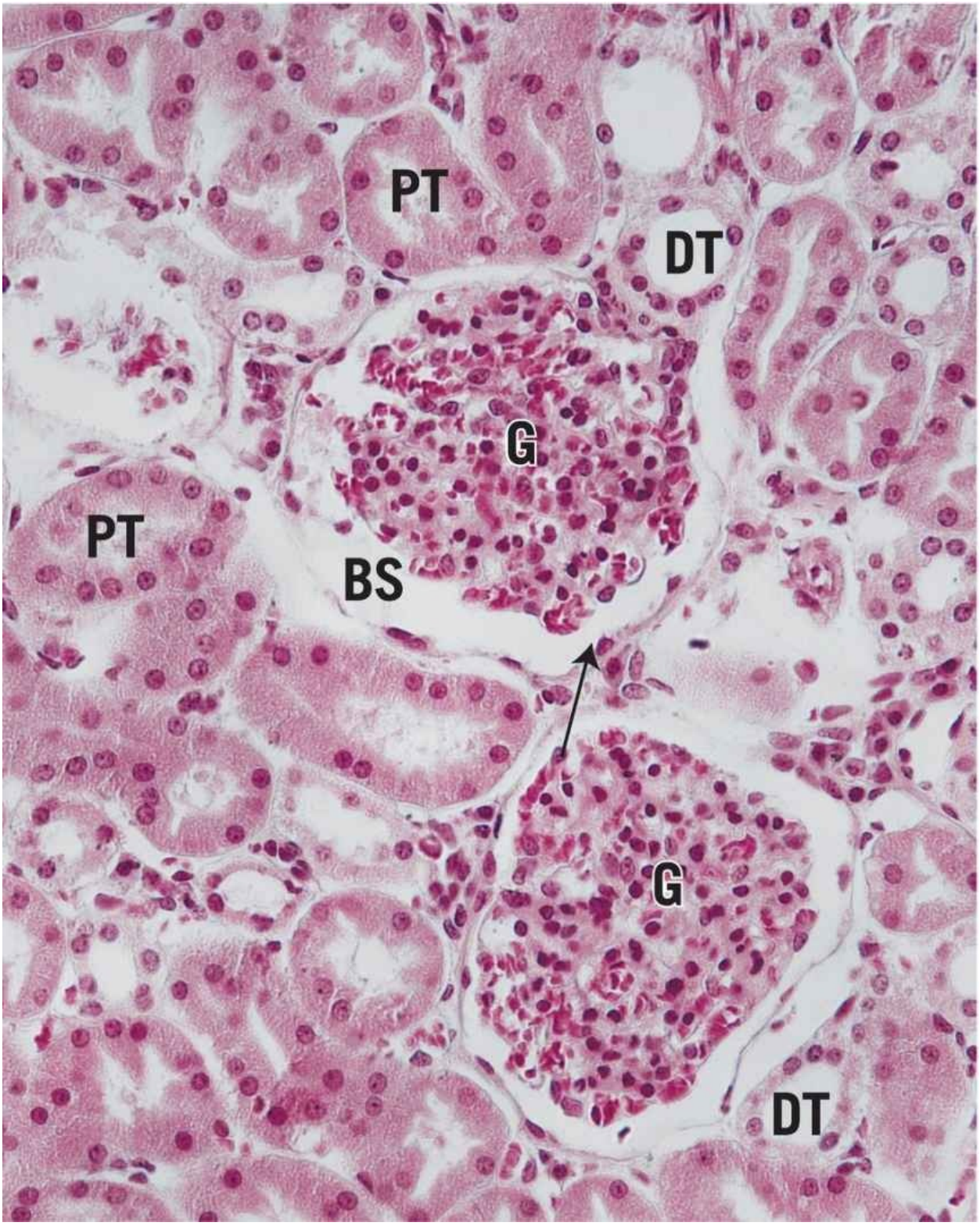

FIGURE 1

FIGURE 2

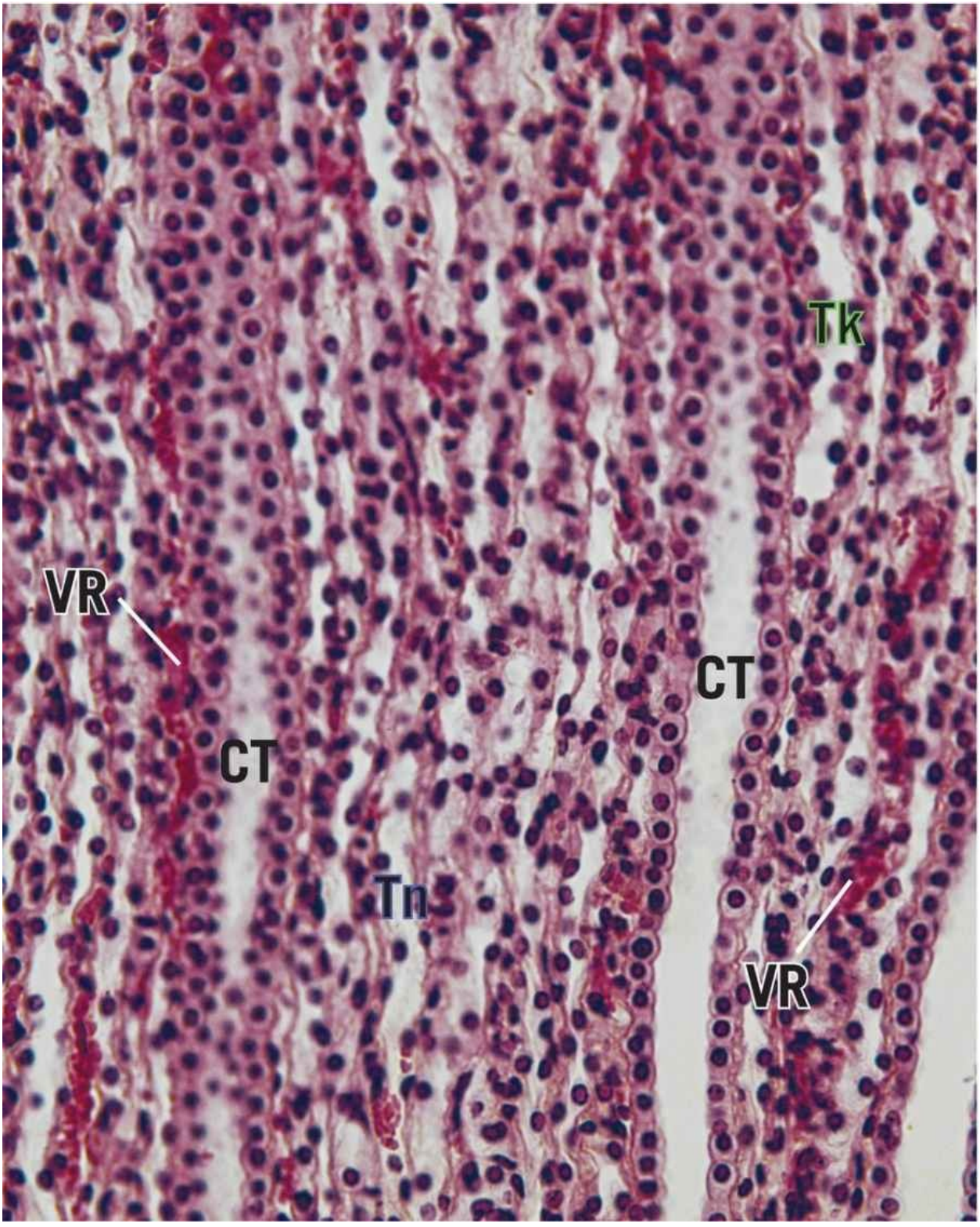

FIGURE 3

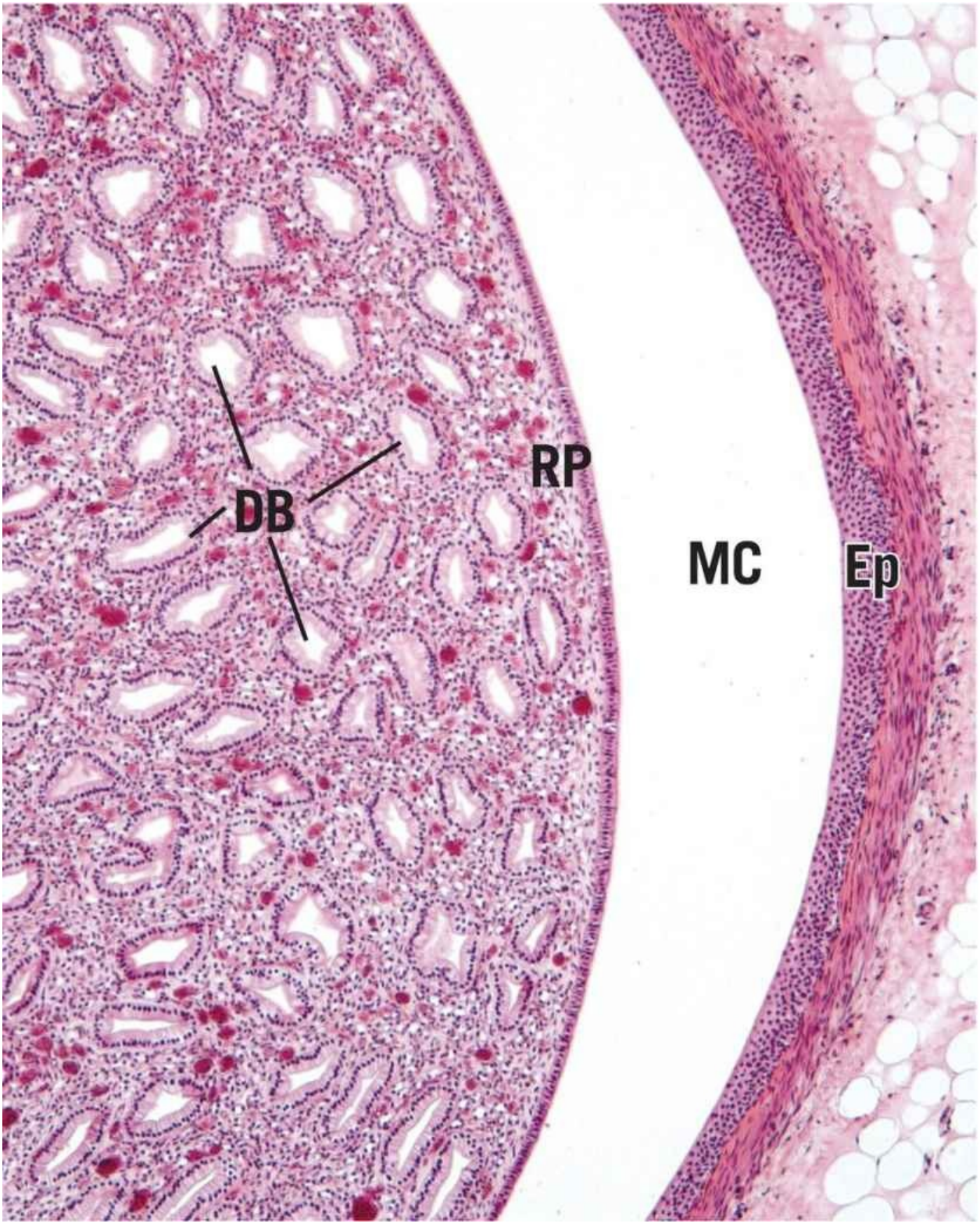

FIGURE 4

REVIEW PLATE 16-2

FIGURE 1 Urinary bladder. Human. Paraffin section. ×56.

The urinary bladder receives urine from the two ureters and stores it in its **lumen** (L) until it is emptied. The mucosa of the bladder is highly folded when empty, but as urine accumulates, the mucosa becomes smoother. The urinary bladder is lined by a **transitional epithelium** (TE) deep to which is the **lamina propria** (LP) that possesses mucous glands of Littré in the vicinity of the urethral opening. The **smooth muscle** (SM) coat of the urinary bladder is arranged in three layers, **inner longitudinal** (IL), **middle circular** (MC), and **outer longitudinal** (OL). Parts of the bladder are covered by **serosa** (*arrow*) and parts by an adventitia.

FIGURE 2 Urinary bladder. Human. Paraffin section. ×540.

The **lumen** (L) of the urinary bladder is lined by a **transitional epithelium** (TE) that is recognizable by the presence of **dome-shaped cells** (DC) at its luminal surface. Deep to the transitional epithelium is the **lamina propria** (LP) that is separated from the epithelium by a basement membrane.

KEY

DC	dome-shaped cell	**L**	lumen	**SM**	smooth muscle
IL	inner longitudinal layer	**LP**	lamina propria	**TE**	transitional epithelium
MC	middle circular layer	**OL**	outer longitudinal layer		

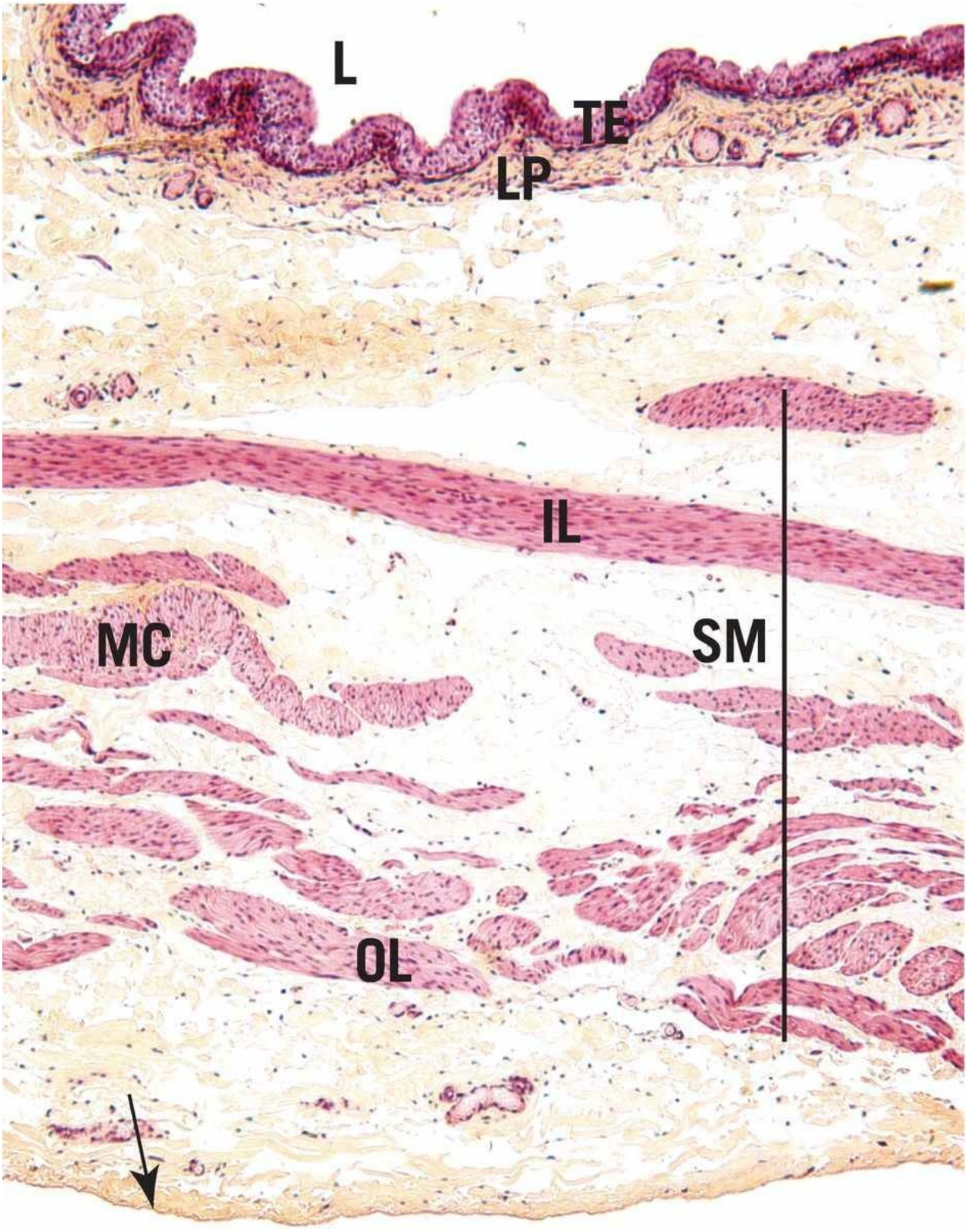

FIGURE 1

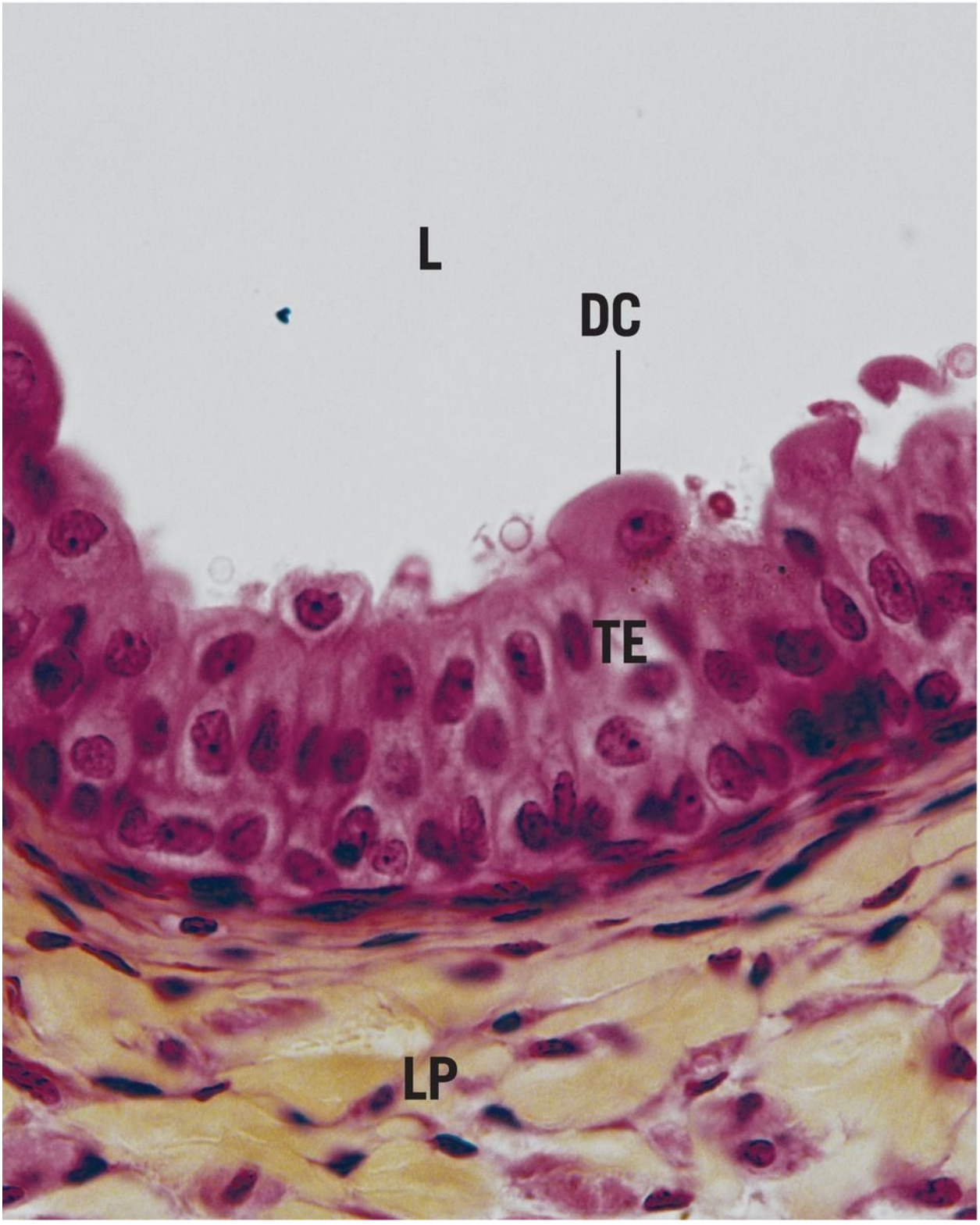

FIGURE 2

Summary of Histological Organization

I. KIDNEY

A. Capsule

The **capsule** is composed of dense, irregular collagenous connective tissue. Occasional **fibroblasts** and blood vessels may be seen.

B. Cortex

The **cortex** consists of parts of **nephrons** and **collecting tubules** arranged in **cortical labyrinths** and **medullary rays**. Additionally, blood vessels and associated connective tissue (**renal interstitium**) are also present.

1. Cortical Labyrinth

The **cortical labyrinth** is composed of **renal corpuscles** and cross sections of **proximal convoluted tubules**, **distal convoluted tubules**, and the **macula densa** region of **distal tubules**. Renal corpuscles consist of **mesangial cells**, **parietal** (simple squamous) and **visceral** (modified to **podocytes**) **layers** of **Bowman's capsule**, and an associated capillary bed, the **glomerulus**, as well as the intervening **Bowman's space**, which receives the ultrafiltrate. The **afferent** and **efferent glomerular arterioles** supply and drain the glomerulus, respectively, at its vascular pole. **Bowman's space** is drained at the **urinary pole** into the **proximal convoluted tubule,** composed of eosinophilic simple cuboidal epithelium with a brush border. The **distal convoluted tubule** profiles are fewer in number and may be recognized by the pale cuboidal epithelial cells. The **macula densa** region of the distal tubule is associated with the **juxtaglomerular** (modified smooth muscle) **cells** of the afferent (and sometimes efferent) glomerular arterioles.

2. Medullary Rays

Medullary rays are continuations of medullary tissue extending into the cortex. They are composed mostly of **collecting tubules**, **pars recta of proximal**

tubules, **ascending thick limbs of Henle's loop**, and blood vessels.

C. Medulla

The **medulla** is composed of **renal pyramids** that are bordered by **cortical columns**. The renal pyramids consist of **collecting tubules** whose simple cuboidal epithelium displays (1) clearly defined lateral cell membranes; (2) **thick descending limbs of Henle's loop**, whose cells resemble those of the proximal tubule; (3) **thin limbs of Henle's loop**, resembling capillaries but containing no blood; and (4) **ascending thick limbs of Henle's loop**, whose cells are similar to those of the distal tubule. Additionally, numerous blood vessels, the **vasa recta**, are also present, as well as slight connective tissue elements, the **renal interstitium**. The apex of the renal pyramid is the **renal papilla**, whose perforated tip is the **area cribrosa**, where the large **collecting ducts** (**of Bellini**) open to deliver the urine into the **minor calyx**.

D. Pelvis

The **renal pelvis**, subdivided into the **minor** and **major calyces**, constitutes the beginning of the main excretory duct of the kidney. The **transitional epithelium** of the minor calyx is reflected onto the renal papilla. The calyces are lined by transitional epithelium. The subepithelial connective tissue of both is loosely arranged and abuts the **muscularis**, composed of **inner longitudinal** and **outer circular** layers of **smooth muscle**. An **adventitia** of loose connective tissue surrounds the muscularis.

II. EXTRARENAL PASSAGES

A. Ureter

The **ureter** possesses a stellate-shaped lumen that is lined by **transitional epithelium**. The subepithelial connective tissue (sometimes said to be subdivided into **lamina propria** and **submucosa**) is composed of a fibroelastic connective tissue. The **muscularis** is again composed of **inner longitudinal** and **outer circular** layers of **smooth muscle**, although in its lower portion near the bladder, a third, **outermost longitudinal** layer of **smooth muscle** is present. The muscularis is surrounded by a fibroelastic **adventitia**.

B. Bladder

The **urinary bladder** resembles the ureter except that it is a much larger structure and does not possess a stellate lumen, although the mucosa of the empty bladder is thrown into folds. The **lamina propria** is fibroelastic in character and may contain occasional **mucous glands** at the internal orifice of the urethra. The **muscularis** is composed of three indefinite layers of smooth muscle: **inner longitudinal**, **middle circular**, and **outer longitudinal**. The circular muscle coat forms the **internal sphincter** at the neck of the bladder. An **adventitia** or **serosa** surrounds the bladder. The urethra is described in Chapter 17, “Female Reproductive System,” and Chapter 18, “Male Reproductive System.”

CHAPTER 17

FEMALE REPRODUCTIVE SYSTEM

CHAPTER OUTLINE

GRAPHICS

Graphic 17-1 Female Reproductive System p. 482
Graphic 17-2 Placenta and Hormonal Cycle p. 483

TABLES

Table 17-1 Characteristics of Ovarian Follicles p. 474
Table 17-2 Phases of the Menstrual Cycle p. 475
Table 17-3 Components of the Placental Barrier p. 476
Table 17-4 Principal Hormones and Factors Produced by the Various Components of the Placenta p. 477

PLATES

Plate 17-1 Ovary p. 484
Figure 1 Ovary
Figure 2 Ovary
Figure 3 Primary follicles
Figure 4 Secondary follicle
Plate 17-2 Ovary and Corpus Luteum p. 486
Figure 1 Graafian follicle
Figure 2 Graafian follicle. Cumulus oophorus
Figure 3 Corpus luteum. Human
Figure 4 Corpus luteum. Human
Plate 17-3 Ovary and Oviduct p. 488
Figure 1 Corpus luteum. Human
Figure 2 Corpus albicans. Human
Figure 3 Oviduct. Human x.s.
Figure 4 Oviduct x.s.
Plate 17-4 Oviduct, Light, and Electron Microscopy (EM) p. 490
Figure 1 Oviduct x.s.
Figure 2 Oviduct x.s.
Figure 3 Oviduct epithelium. Human (EM)
Plate 17-5 Uterus p. 492
Figure 1 Uterus. Follicular phase. Human
Figure 2 Uterus. Follicular phase. Human
Figure 3 Uterus. Luteal phase. Human
Figure 4 Uterus. Early luteal phase. Human
Plate 17-6 Uterus p. 494
Figure 1 Uterus. Midluteal phase. Human
Figure 2 Uterus. Late luteal phase. Human
Figure 3 Uterus. Menstrual phase. Human
Figure 4 Uterus. Menstrual phase. Human
Plate 17-7 Placenta and Vagina p. 496
Figure 1 Placenta. Human
Figure 2 Placenta. Human
Figure 3 Vagina l.s.
Figure 4 Vagina. Human l.s.
Plate 17-8 Mammary Gland p. 498
Figure 1 Mammary gland. Inactive. Human
Figure 2 Mammary gland. Lactating. Human
Figure 3 Mammary gland. Lactating. Human
Figure 4 Mammary gland. Nipple. Human
Review Plate 17-1 p. 500
Figure 1 Ovary cortex. Rabbit. Paraffin section
Figure 2 Ovary cortex. Rabbit. Paraffin section
Figure 3 Primary follicles. Monkey. Paraffin section
Figure 4 Secondary follicles. Monkey. Paraffin section
Review Plate 17-2 p. 502
Figure 1 Uterus. Menstrual phase. Human. Paraffin section
Figure 2 Uterus. Late luteal (secretory) phase. Human. Paraffin section
Figure 3 Mammary gland. Lactating. Human. Paraffin section
Figure 4 Vagina. Human. Paraffin section

The female reproductive system (see Graphic 17-1) is composed of the ovaries, genital ducts, external genitalia, and the mammary glands, although, in a strict sense, the mammary glands are not considered to be genital organs. The reproductive system functions in the propagation of the species and is under the control of a complex interplay of hormonal, neural, and, at least in the human, psychologic factors.

Ovary

Each **ovary** is a small, almond-shaped structure whose thick connective tissue capsule, the **tunica albuginea**, is covered by a **simple squamous** to **cuboidal mesothelium** known as the **germinal epithelium** (a modified mesothelium). The ovary is divisible into the **cortex** rich in ovarian follicles and the medulla, a highly vascular connective tissue stroma.

- The **cortex**, located just deep to the tunica albuginea, houses the female germ cells, **oogonia**, which have undergone a series of cell divisions to form numerous **primary oocytes**.
    - Each primary oocyte is surrounded by a layer of epithelial cells, known as **follicular cells** and these two structures together constitute an **ovarian follicle**.
    - Under the influence of **oocyte maturation inhibitor**, secreted by the follicular cells, the oocyte remains in **meiosis I** until ovulation. At that time, the follicular cells release **meiosis-inducing substance,** which, in conjunction with a surge of **luteinizing hormone (LH)** released by the **anterior pituitary**, causes both the completion of meiosis I and the transformation of the primary oocyte into a **secondary oocyte** and its release from the ovary.
    - Before ovulation can occur, the follicles undergo maturation, driven initially by local factors and later by **follicle-stimulating hormone (FSH)** released by the anterior pituitary. The follicles enlarge, are modified, become encapsulated by the ovarian **stroma** (connective tissue), and mature.
- The **medulla** is a highly vascularized loose connective tissue stroma rich in fibroblasts and estrogen-secreting **interstitial cells**.
    - Additionally, occasional **hilar cells** are present in the medulla; these cells resemble interstitial cells of the testis, and they manufacture a small amount of androgens.

Ovarian Follicles

The follicle passes through various maturational stages, from the **primordial follicle (nongrowing follicle)**, through several stages of follicles, collectively known as **growing follicles**, namely, **unilaminar primary**, **multilaminar primary**, **secondary**, and, finally, the **graafian (mature) follicle**.

- The **primordial follicle** is composed of a **primary oocyte** surrounded by a

single layer of flattened follicular cells.

- As maturation progresses, the follicular cells become cuboidal in shape, and the follicle is referred to as a **unilaminar primary follicle**.
- **Multilaminar primary follicles** display a primary oocyte surrounded by several layers of follicular cells and an intervening **zona pellucida**, as well as an externally positioned **theca interna** (see Table 17-1).
- With further growth of the follicle, accumulations of follicular fluid in the intercellular spaces of the follicular cells form. At this point, the entire structure is known as a **secondary follicle**, and it presents a well-developed:
  - zona pellucida and a clearly distinguishable basement membrane, that is surrounded by both a theca interna and a theca externa.
- As maturation progresses, the **graafian follicle** (also referred to as the **mature follicle**) stage is reached.
  - This large structure (as much as 2.5 cm in diameter near the time of ovulation) is characterized by a follicular fluid containing central antrum whose wall is composed of the **membrana granulosa**.
  - Jutting into the antrum is the **cumulus oophorus** housing the primary oocyte and its attendant zona pellucida and **corona radiata**.
  - The membrana granulosa is separated from the theca interna by the basement membrane.
  - The theca externa merges imperceptibly with the surrounding ovarian stroma.
  - Several graafian follicles develop during an ovulatory cycle, but (usually) only one will release its oocyte and that is known as the **dominant (graafian) follicle**.
  - The dominant follicle, mostly because of the activity of **luteinizing hormone**, ruptures, thus releasing the oocyte with its attendant follicular cells.

Table 17-1 Characteristics of Ovarian Follicles

Stage of Follicle	Primary Oocyte Diameter	Follicular Cells	Hormone Dependency	Theca Folliculi
Primordial	25 μm	Single layer, squamous	Local factors	Not present
Unilaminar primary	100–120 μm	Single layer, cuboidal	Local factors	Not present
Multilaminar primary	150 μm	Several layers, cuboidal	Local factors	Present
Secondary	200 μm	Several layers, cuboidal with some follicular fluid in the extracellular spaces	Follicle-stimulating hormone (FSH)	Present
Graafian	>200 μm	Membrana granulosa; cumulus oophorus; corona radiata; antrum filled with liquor folliculi	FSH	Present
Dominant graafian	up to 2.5 cm	Same as in graafian follicle	Is not FSH dependent, luteinizing hormone (for ovulation)	Present

Corpus Luteum and Corpus Albicans

Once the graafian follicle loses its oocyte, it becomes transformed into the **corpus hemorrhagicum**. Within a couple of days, the corpus hemorrhagicum is transformed into the **corpus luteum**, a yellow glandular structure that secretes **progesterone**, a hormone that suppresses LH release by inhibiting gonadotropin-releasing hormone (GnRH) and facilitates the thickening of the uterine endometrium. Additionally, **estrogen** (inhibitor of FSH) and **relaxin** (which causes the fibrocartilage of the pubic symphysis to become more pliable) are also released by the corpus luteum.

The transformation into the corpus luteum is due to both local factors such as IGF-I (insulin-like growth factor-I) and IGF-II as well as the hormones LH and prolactin. This process involves the several steps, including:

- the breakdown of the basement membrane between the theca interna and the granulosa cells,
- collapse and folding of the former graafian follicle upon itself,
- resorption of the blood from the corpus hemorrhagicus, and
- its replacement by fibrous connective tissue.

Additionally, the cells of the graafian follicle also become altered, in that theca interna cells transform into theca lutein cells and the granulosa cells become transformed into granulosa lutein cells. In case pregnancy does not occur, the corpus luteum **atrophies**, a process known as **luteolysis**, and the absence of estrogen and progesterone will once again permit the release of FSH and LH from the adenohypophysis. In this case, the corpus luteum is known as the **corpus luteum of menstruation** and will degenerate into the **corpus**

albicans.

Genital Ducts

The genital ducts are composed of the two oviducts and the single uterus.

Oviduct

Each **oviduct (fallopian tube)** is a short muscular tube leading from the vicinity of the ovary to the uterine lumen (see Graphic 17-1). The oviduct is subdivided into four regions:

- the **infundibulum** (whose **fimbriae** approximate the ovary),
- **ampulla**,
- **isthmus**, and the
- **intramural portion**, which pierces the wall of the uterus.

The mucosa of the oviduct, composed of a simple columnar epithelium and a vascular lamina propria, is extensively folded in the infundibulum and ampulla, but the folding is reduced in the isthmus and intramural portions. The simple columnar epithelium is composed of two types of cells:

- **ciliated columnar cells**, whose cilia beat toward the uterus to transport the fertilized egg into the uterus for implantation, and
- **peg cells**, which are also columnar but have no cilia. Their apical region is expanded and houses the secretory product that these cells release
    - **factors for the capacitation** of spermatozoa and a
    - **nutrient-rich medium** that nourishes the spermatozoa as well as the fertilized ovum traveling toward the uterus.

The mucosa is surrounded by a thick smooth muscle coat composed of a poorly defined inner circular and outer longitudinal layers which, via peristaltic action, assists the cilia to propel the fertilized egg to the uterus. The muscular coat of the oviduct is covered by a serosa, whereas its intramural portion is embedded in the uterus and is surrounded by uterine connective tissue.

Uterus

The **uterus**, a pear-shaped viscus, is divisible into a **fundus**, **body**, and **cervix**.

During pregnancy, it is this organ that houses and supports the developing embryo and fetus. The uterus is composed of a thick, muscular **myometrium** (covered by serosa and/or adventitia) and a spongy mucosal layer, the **endometrium**.

The endometrium, composed of an epithelially lined lamina propria, with its superficial functional and deep basal layers, undergoes hormonally modulated cyclic changes during the menstrual cycle. The three stages of the endometrium are the:

- **follicular (proliferative) phase**,
- **luteal (secretory) phase**, and the
- **menstrual phase** (see Table 17-2).

Table 17-2 Phases of the Menstrual Cycle

Phases of the Cycle	Length (d)	Hormone Involved	Endometrial Characteristics
Menstrual	3–4	Reduced levels of estrogens and progesterone	Helical arteries are shut down, resulting in necrosis and sloughing of functionalis layer of the endometrium; epithelial cells in the base of the uterine glands (located in the basal layer of the endometrium) start to reepithelialize the uterine endometrium.
Proliferative (follicular)	10	Increased blood levels of follicle-stimulating hormone (FSH) and estrogens; at the end of the proliferative phase, estrogen, FSH, and luteinizing hormone (LH) blood levels peak.	The denuded surface of the endometrium becomes reepithelialized, the functionalis layer becomes thickened (~3 mm thick), and its helical arteries are reestablished and begin to become coiled; uterine glands are not as yet coiled but begin secretion.
Secretory (luteal)	14	Estrogen levels rise in the blood and progesterone blood levels peak; FSH and LH blood levels are decreased.	Helical arteries and uterine glands of the functionalis become highly coiled; the functionalis reaches its full thickness (~5 mm thick); the uterine glands are filled with their secretory products; cells of the stroma undergo decidual reaction and accumulate glycogen and lipids that provide nutrients for the blastocyst embedding itself in the endometrium.

Cervix of the Uterus

The **cervix** is the inferior aspect of the uterus, and it protrudes into the vagina. The lumen (canal) of the cervix is continuous with the lumen of the uterus (superiorly) and the vaginal canal (inferiorly).

- The **wall of the cervix** is thick and is composed of a dense irregular fibroelastic connective tissue housing some smooth muscle cells and branched cervical glands.
    - The **cervical glands** produce a serous secretion that lubricates the

vagina.

    - After fertilization, these glands produce a thick, viscous mucus that impedes the entry of additional spermatozoa and microorganisms into the uterine lumen.

- The superior aspect of its lumen is lined by a **simple columnar epithelium** whose cells secrete a mucous substance.
- The inferior aspect of the lumen is lined by a stratified squamous nonkeratinized epithelium that is continuous with the vaginal epithelium.
- The thick cervical wall becomes thinner and less rigid at parturition due to the effects of the hormone **oxytocin**.

Fertilization, Implantation, and the Placenta

Fertilization and Implantation

The union of the haploid sperm pronucleus with the pronucleus of the haploid ovum is known as **fertilization**, whereby a new diploid cell, the **zygote**, is formed. Fertilization usually occurs in the **ampulla** of the oviduct.

- As the zygote travels along the oviduct, it undergoes mitotic cell division, known as **cleavage**, to form a solid cluster of cells, known as the **morula**. By the fourth day after fertilization, the morula enters the lumen of the uterus.
- Once in the uterus, the cells of the morula rearrange themselves to form a hollow structure, the **blastocyst**, whose fluid-filled cavity also houses a small cluster of cells, the **inner cell mass (embryoblasts)** responsible for the formation of the embryo.
- Approximately 5 to 6 days after fertilization, the cells at the periphery of the blastocyst, the **trophoblasts**, proliferate and initiate the process of **implantation** into the endometrium. By the ninth day post fertilization, the implantation is complete.
- As the trophoblasts proliferate, they form an inner cellular layer, the **cytotrophoblasts**, and an outer syncytial layer, the **syncytiotrophoblasts**.
    - The syncytiotrophoblasts will initiate the formation of the **embryonic portion of the placenta**.
    - In response to the invasion of the syncytiotrophoblasts, the endometrium

will initiate the formation of the **maternal portion of the placenta**.

Placenta

During pregnancy, the uterus participates in the formation of the **placenta**, a highly vascular structure that permits the exchange of various materials between the maternal and fetal circulatory systems (see Graphic 17-2). It must be stressed that the exchange occurs without the commingling of the maternal and fetal bloods and that the placenta is derived from both maternal and fetal tissues. The roles of the trophoblasts and the endometrium are as follows.

- The syncytiotrophoblasts and cytotrophoblasts form the **chorion**, the precursor of the **chorionic plate** from which the chorionic villi will arise.
- The **endometrium** in contact with the chorion becomes modified to form the **decidua** with its three regions:
    - **decidua basalis**, the richly vascularized maternal portion of the placenta, that induces the trophoblasts to form the chorionic villi;
    - **decidua capsularis**, the tissue separating the lumen of the uterus from the embryo and will be known as the **chorion laeve**; and
    - **decidua parietalis**, the endometrial tissue between the uterine lumen and the myometrium.

Initially, the **chorionic villi** are slender structures and are known as **primary villi**. Once they are invaded by mesenchymal cells and fetal capillary networks, they become more substantial and their population of cytotrophoblasts decreases because they become incorporated into the syncytiotrophoblasts; in this manner, the primary villi become known as **secondary villi**.

- As the placenta is forming, the decidua basalis develops large, blood-filled vascular channels, known as **lacunae**, and the secondary villi protrude into these “lakes” of maternal blood, supplied by maternal arterioles and drained by maternal venules.
- Secondary villi grow into these lacunae, and some of the villi contact and fuse with the decidua basalis (**anchoring villi**), whereas other secondary villi (**free villi**) resemble fingers that are immersed in water.
    - The fetal capillary beds of the anchoring and free villi are located adjacent to the syncytiotrophoblasts and lie in close proximity of the maternal blood in the lacunae.

- Oxygen and nutrients in the maternal blood diffuse through the villi to reach the fetal capillaries.
- Carbon dioxide and waste products in the fetal blood also diffuse through the villi to reach the maternal blood in the lacunae.
- The exchange of gases and material occurs by passing through the **placental barrier** whose components are listed in Table 17-3.

Table 17-3 Components of the Placental Barrier

Endothelial cells of the fetal capillary
Basal lamina of the fetal endothelium
Connective tissue of the secondary villus
Basal lamina of the cytotrophoblasts
Cytotrophoblasts
Syncytiotrophoblasts

In addition to its role in the delivery of nutrients and oxygen to the fetus and exchanging it for the fetal waste products, the placenta also manufactures hormones and factors necessary for the maintenance of pregnancy and the delivery of the fetus (see Table 17-4).

Table 17-4 Principal Hormones and Factors Produced by the Various Components of the Placenta

Syncytiotrophoblasts	Cytotrophoblasts	Decidua Cells
Estrogens	Gonadotropin-releasing hormone	Insulin-like growth factor binding proteins
Progesterone	Corticotropin-releasing hormone	Relaxin
Chorionic gonadotropin	Thyrotropin-releasing hormone	Prolactin
Chorionic somatotropin	Growth hormone–releasing hormone	Prostaglandins
Placental growth hormone	Inhibin	
Leptin	Activin	
	Leptin	
	Insulin-like growth factors I and II	

Vagina

The **vagina**, an 8- to 9-cm-long muscular sheath, extending from the cervix of the uterus to the vestibule, is adapted for the reception of the penis during copulation and for the passage of the fetus from the uterus during birth. The wall of the vagina is composed of three layers: the mucosa, muscularis, and the adventitia.

- The **mucosa** consists of a stratified squamous epithelium and a loose, fibroelastic connective tissue layer, the lamina propria.
    - Frequently, in a virgin, the external orifice of the vagina is partially occluded by the **hymen**, a thin, somewhat vascular connective tissue membrane, covered on both sides by stratified squamous epithelium.
- The **muscularis** is composed of a mostly longitudinally disposed smooth muscle layer interspersed with some circularly arranged fibers. At its external orifice, the muscularis of the vagina possesses a sphincter, composed of circularly arrayed smooth muscle fibers.
- The **adventitia** is a dense fibroelastic connective tissue that affixes the vagina to the surrounding pelvic connective tissue.

External Genitalia

The **external genitalia**, composed of **labia majora**, **labia minora**, **clitoris**, and **vestibular glands**, are also referred to as the **vulva**. These structures are richly innervated and function during sexual arousal and copulation.

Mammary Gland

The **mammary glands**, highly modified **sweat glands**, are identical in males and females until the onset of puberty, when, due to hormonal influences, the female breasts develop. Technically, the mammary glands are not considered to belong in the reproductive system, but historically they have been discussed along with the female reproductive system and this Atlas follows that tradition.

In the mature female, the mammary gland is composed of numerous individual compound glands, each of which is considered a lobe, where each lobe is drained by a **lactiferous duct** that delivers **milk**, the secretion of the mammary glands, onto the surface of the nipple. The pigmented region of the skin surrounding the nipple, known as the **areola**, is richly endowed by sweat,

sebaceous, and areolar glands.

- During pregnancy, several hormones interact to promote the development of the secretory units of the mammary gland. Cells of the **terminal interalveolar ducts** proliferate to form secretory **alveoli**.
    - The hormones involved in promoting this process are **progesterone**, **estrogen**, and **human chorionic mammotropin** from the placenta and **lactogenic hormone (prolactin)** from the **acidophils** of the adenohypophysis.
- Alveoli and terminal interalveolar ducts are surrounded by **myoepithelial cells** that contract as a result of the release of **oxytocin** from the neurohypophysis (in response to suckling), forcing milk out of the breast (**milk ejection reflex**).
    - **Milk** is composed of water, proteins, lipids, and lactose.
        - However, milk secreted during the first few days (**colostrum**) is different, in that it is rich in vitamins, minerals, **lymphoid cells**, and proteins, especially **immunoglobulin A**, providing antibodies and immunologic support for the neonate for the first few months of life.

Histophysiology

I. REGULATION OF FOLLICLE MATURATION AND OVULATION

Early development of the follicle from the primordial through the unilaminar primary follicle stage is dependent on local factors, such as **calcium ions**, **insulin-like growth factors**, **epidermal growth factor**, as well as **transcription factors** of various homeobox and other genes. Development of the multilaminar primary follicle depends on the presence of growth factors that are released by the primary oocyte; these include **bone morphogenic protein**, **growth differentiation factor**, and **activin**. Additionally, the **follicular cells** also release factors, such as **stem cell factor (kit ligand)** whose appearance cause both the primary oocyte and nearby granulosa cells to **place stem cell factor receptors**

on their cell membranes. The stromal connective tissue cells surrounding the follicular cells of the multilaminar primary follicle begin to differentiate into two layers, the **theca interna**, close to the follicular cells and the more peripherally located **theca externa**. Cells of the theca interna express **LH receptors** on their cell membranes, and **follicular cells** (also known as **granulosa cells**) begin to accumulate fluid (**liquor folliculi**) in their extracellular spaces, transforming the multilaminar primary follicle into a **secondary follicle**. The follicular cells also express **follicle-stimulating hormone receptors (FSH receptors)** on their cell membranes. Continued development of the secondary follicle depends on the presence of FSH whose release from the anterior pituitary is dependent on **gonadotropin-releasing hormones** from the hypothalamus.

- **FSH** not only induces secondary follicles to mature into graafian follicles but also causes cells of the **theca interna** to secrete **androgens**. Androgens manufactured by the theca interna cells are transferred across the basement membrane and enter the granulosa cells, which convert the androgens into **estrogens**.
- The granulosa cells also secrete more liquor folliculi, which contains various hormones, such as **inhibin**, **activin**, **progesterone**, **estrogen**, and **folliculostatin**.
    - These hormones assist in the feedback regulation of FSH release. Moreover, as estrogen reaches a threshold level, it causes a surge of LH release.
- The **LH surge** results not only in resumption of meiosis I in the primary oocyte and initiation of meiosis II in the (now) secondary oocyte but also in **ovulation**.
    - Additionally, LH induces the development of the **corpus luteum** from the **theca interna** and **membrana granulosa** of the graafian follicle.

The presence of FSH is absolutely necessary for the continued development of the ovarian follicles once they reach the secondary follicle stage. This is also true for the graafian follicle development. Then an interesting phenomenon occurs; one (or occasionally two) of the graafian follicles begins to overtake and exceed the development of the other graafian follicles and becomes known as the **dominant follicle**, and it is no longer FSH dependent. The dominant follicle begins to manufacture and release the hormone **inhibin** that prevents the anterior pituitary from releasing FSH. The sudden lack of FSH results in the atrophy of all of the FSH-dependent follicles, and the dominant follicle happily proceeds to

ovulation. As the FSH-dependent follicles degenerate, they undergo fibrosis and become scar-like temporary structures known as **corpora fibrosum** that resemble a corpus albicans but are considerably smaller in size.

II. UTERINE RESPONSE TO HORMONES

A. Endometrium

The **endometrium** is separated into a deeper basal and a more superficial functional layer, each with its own blood supply.

- The **basal layer**, which remains intact during menstruation, is served by short **straight arteries** and is occupied by the base of the **uterine glands**.
- The **functional layer**, served by the **helicine (coiled) arteries**, undergoes hormonally modulated cyclic changes.
    - **FSH** facilitates the **proliferative phase (follicular phase)**, a thickening of the endometrium and the renewal of the connective tissue, glandular structures and blood vessels (**helicine arteries**) subsequent to the menstrual phase.
    - **LH** facilitates the **secretory phase (luteal phase)**, characterized by the further thickening of the endometrium, coiling of the endometrial glands, accumulation of glandular secretions, and further coiling and lengthening of the **helicine arteries**.
    - Decreased levels of LH and progesterone are responsible for the **menstrual phase**, which begins with long-term, intermittent **vasoconstriction** of the helicine arteries, with subsequent necrosis of the vessel walls as well as of the endometrial tissue of the functional layer.
- It should be understood that the basal layer is unaffected because it is being supplied by the straight arteries.
- During relaxation (between events of vasoconstriction), the helicine arteries rupture, and the rapid blood flow dislodges the blood-filled necrotic functional layer, which becomes sloughed as the **hemorrhagic discharge**, so that only the basal layer of the endometrium remains as the lining of the uterus.

B. Myometrium

During pregnancy, the smooth muscle cells of the myometrium undergo both **hypertrophy** and **hyperplasia**, increasing the thickness of the muscle wall of the uterus. The smooth muscle cells increase from the 50 ⋆m length of the nonpregnant uterus to as much as 500 ⋆m in the gravid uterus.

- Additionally, these smooth muscle cells also acquire **gap junctions** that facilitate their coordinated contractile actions.
- At parturition, **oxytocin** and **prostaglandins** cause the uterine muscles to undergo rhythmic contractions that assist in expelling the fetus.
    - Subsequent to delivery, the lack of estrogen is responsible for **apoptosis** of many of the smooth muscle cells with a consequent reduction in the thickness of the myometrium.

CLINICAL CONSIDERATIONS

Papanicolaou (Pap) Smear

The Papanicolaou (Pap) smear is performed as part of routine gynecological examination to examine stained exfoliative cells of the lining of the cervix and vagina. Evaluation of the smeared cells permits the recognition of precancerous conditions as well as cancer of the cervix. An annual smear test is recommended for most women since cervical cancer is relatively slow growing, and the Pap smear is an extremely cost-effective procedure that has been responsible for the early detection of cervical cancer and for saving lives of affected individuals.

Gonorrhea

Gonorrhea is a sexually transmitted bacterial infection caused by the gram-negative diplococcus *Neisseria gonorrhoeae*. In the United States, over a million cases of gonorrhea occur annually. Frequently, this sexually transmitted disease (STD) is responsible for pelvic inflammatory disease and for acute salpingitis.

Pelvic Inflammatory Disease (PID)

Pelvic inflammatory disease (PID) is infection of the cervix, uterus, fallopian tubes, and/or ovary, usually a sequel to microbial infection. Individuals

suffering from PID exhibit tenderness and pain in the lower abdominal region, fever, unpleasant-smelling vaginal discharge, and episodes of abnormal bleeding.

Adenomyosis

Adenomyosis is a common condition in which the endometrial glands invade the myometrium and cause the uterus to enlarge, occasionally becoming two or three times its normal dimensions. In most women, adenomyosis has no symptoms, and it is only on gynecological examination that the condition is discovered. When it becomes symptomatic, the woman is usually between 35 and 50 years of age, she may experience pain during intercourse, and she notices an increase in menstrual flow as well as bleeding between periods. Although the condition is benign, if the symptoms are severe and uncontrollable, hysterectomy may be indicated.

Endometriosis

Endometriosis is distinguished by the presence of ectopic endometrial tissue dispersed to various sites along the peritoneal cavity. Occasionally, the tissues may migrate to extraperitoneal areas, including the eyes and brain. The etiology of this disease is not known. In some cases, the lesions of endometriosis involve small cysts attached separately or in small clumps on the visceral or parietal peritoneum.

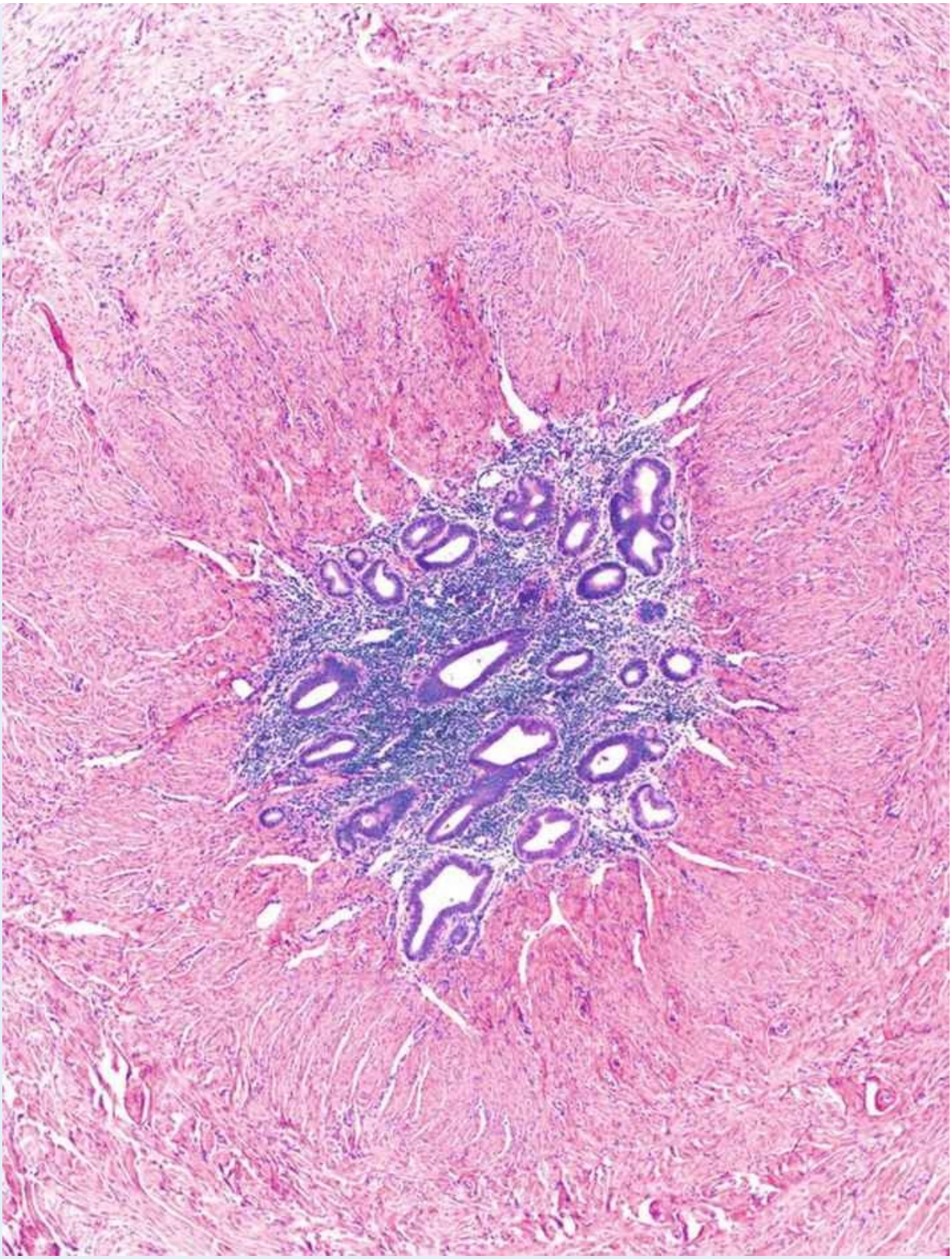

This photomicrograph is from the fallopian tube of a female patient with

endometriosis. Observe that uterine glands and stroma occupy the lumen of the oviduct. (Reprinted from Mills SE, et al., eds. Sternberg's Diagnostic Surgical Pathology, 5th ed. Philadelphia: Lippincott Williams & Wilkins, 2010. p. 2377, with permission.)

Endometrial Carcinoma

Endometrial carcinoma is a malignancy of the uterine endometrium usually occurring in postmenopausal women. The most common type of endometrial cancer is adenocarcinoma. Since during the early stages the cancer cells do not invade the cervix, Pap smears are not very effective in diagnosing this disease until it has entered its later stages. The major symptom of endometrial cancer is abnormal uterine bleeding.

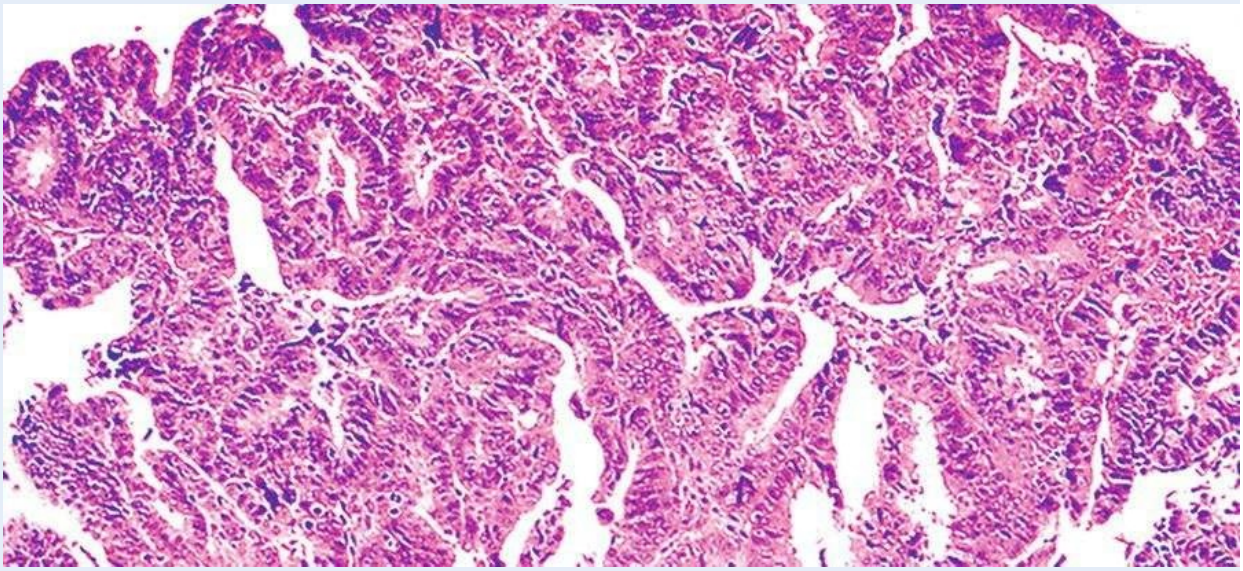

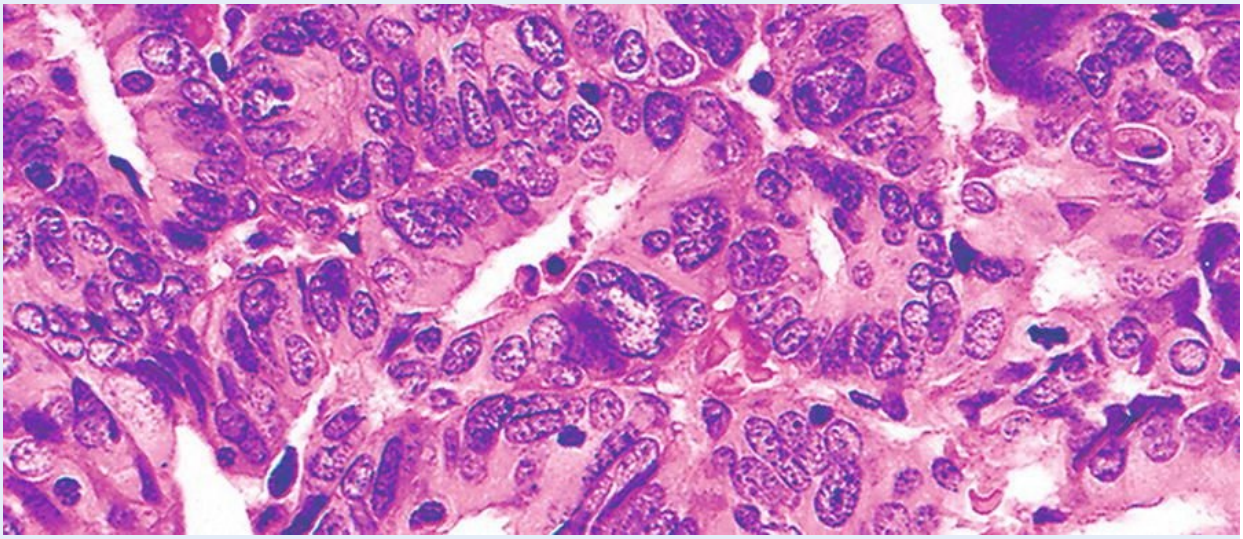

This photomicrograph is from the uterus of a female patient with grade 1 carcinoma of the endometrium. **Top**: Observe that the uterine glands are very crowded with a scant amount of connective tissue between the glands. **Bottom**: The cells of the gland are interspersed with malignant cells displaying cytologic atypia. (Reprinted from Mills SE, et al., eds. Sternberg's Diagnostic Surgical Pathology, 6th ed. Philadelphia: Lippincott Williams & Wilkins, 2015. p. 2461, with permission.)

Hydatidiform Mole

Occasionally, an ovum does not develop normally and instead of becoming a fetus forms a mass of tissue that initially mimics pregnancy, or, in some patients, after delivery, remnants of placental tissue may proliferate. Known as a hydatidiform mole, these growths increase in size much faster than would a fetus. When the physician does not hear a heartbeat, the patient's abdomen swells more than expected, and the patient complains of vomiting and severe nausea, a hydatidiform mole should be suspected. This is especially true in individuals who complain of a vaginal discharge of grape-like clusters of tissue. In most of the cases, the hydatidiform mole resorbs on its own. Only in about 20% of the cases does it become invasive and in very rare cases does it become malignant (then it is known as a choriocarcinoma).

Paget's Disease of the Nipple

Paget's disease of the nipple usually occurs in elderly women and is associated with breast cancer of ductal origin. Initially, the disease manifests as scaly or crusty nipple frequently accompanied by a fluid discharge from the nipple. Usually the patient has no other symptoms and frequently neglects the condition.

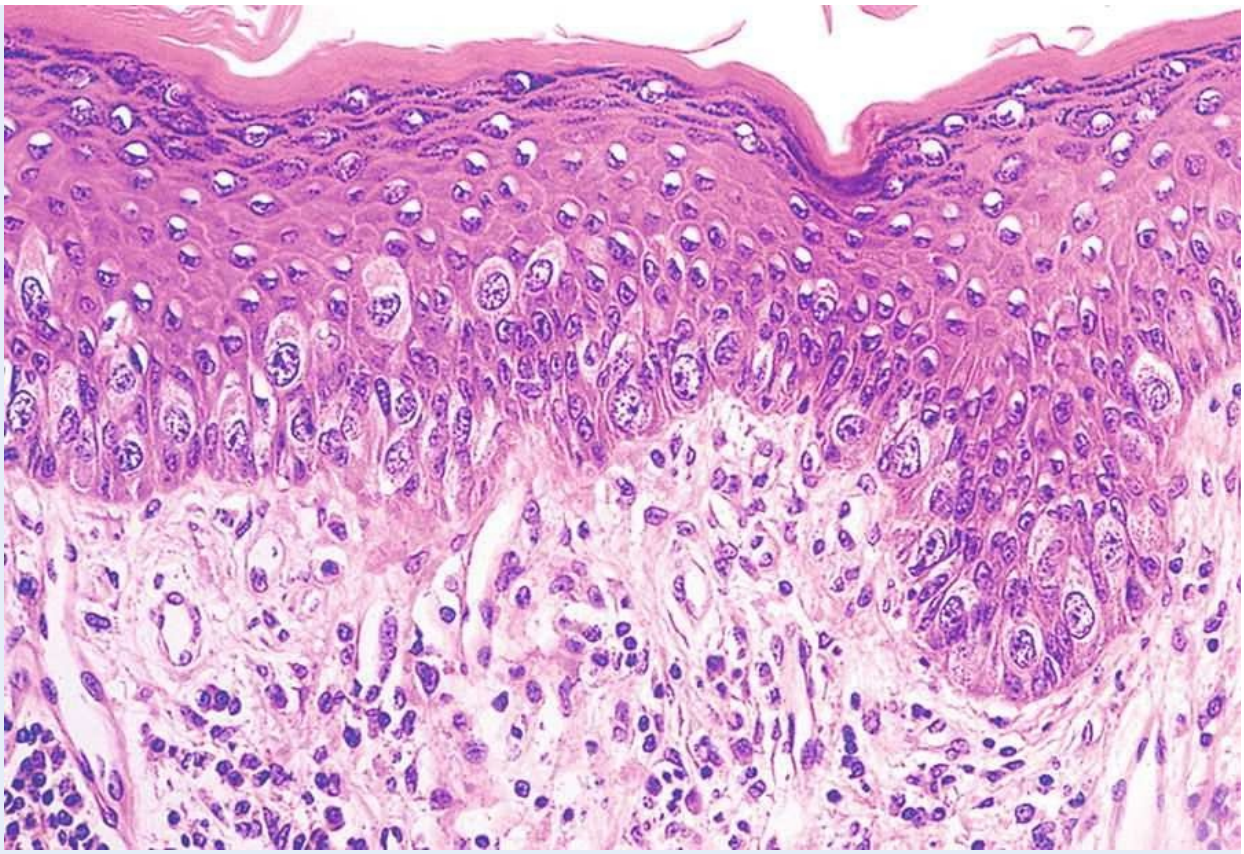

This photomicrograph is from the nipple of a female patient with Paget's disease of the nipple. Note the large Paget cells throughout the basal aspect of the stratified squamous keratinized epithelium, with their light pink cytoplasm, vesicular-appearing nuclei, and large nucleoli. (Reprinted from Mills SE, et al., eds. Sternberg's Diagnostic Surgical Pathology, 6th ed. Philadelphia: Lippincott Williams & Wilkins, 2015. p. 324, with permission.)

GRAPHIC 17-1 Female Reproductive System

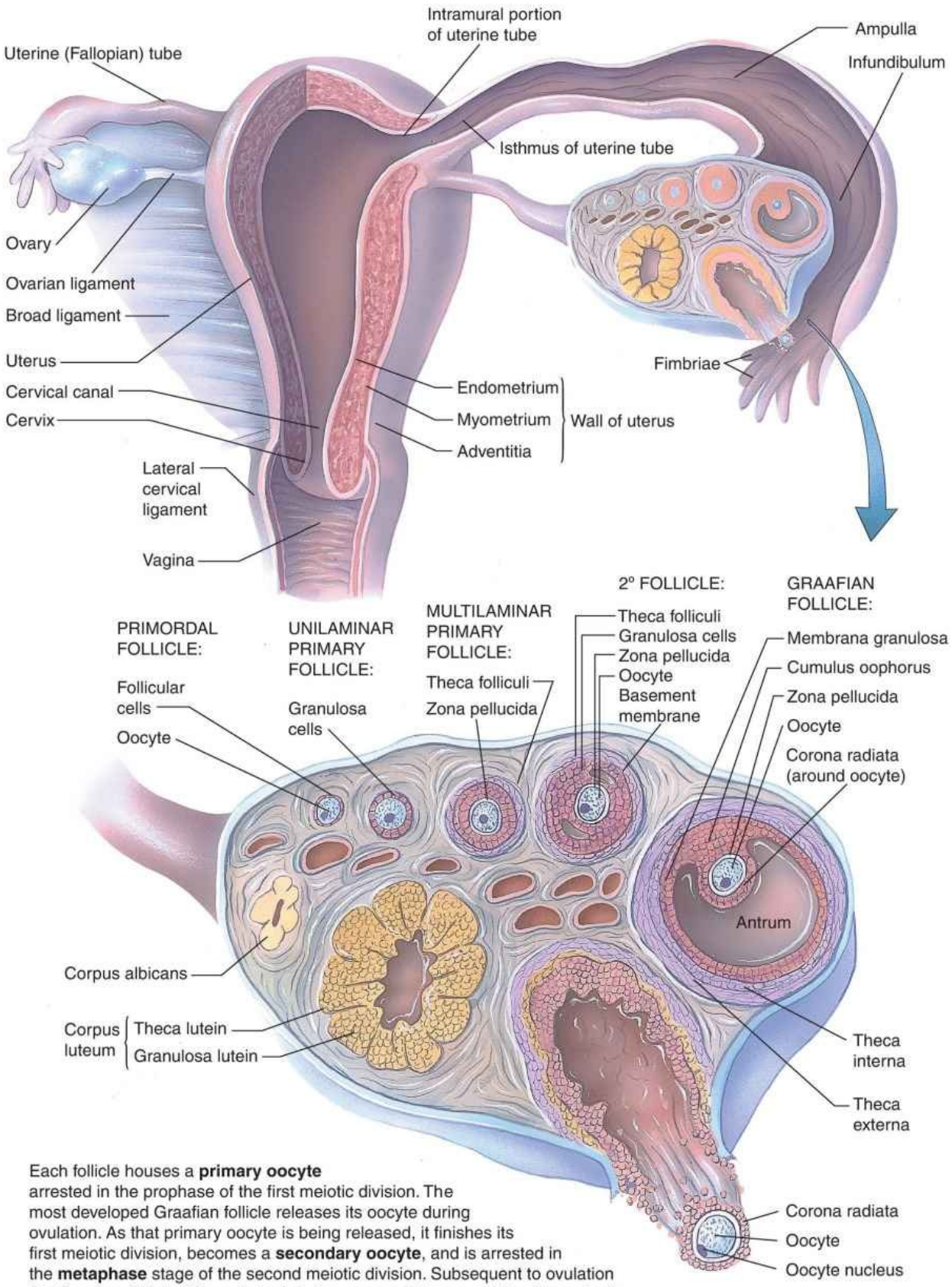

Each follicle houses a **primary oocyte** arrested in the prophase of the first meiotic division. The most developed Graafian follicle releases its oocyte during ovulation. As that primary oocyte is being released, it finishes its first meiotic division, becomes a **secondary oocyte**, and is arrested in the **metaphase** stage of the second meiotic division. Subsequent to ovulation the Graafian follicle differentiates into the **corpus luteum**, which will eventually degenerate into the **corpus albicans**.

GRAPHIC 17-2 Placenta and Hormonal Cycle

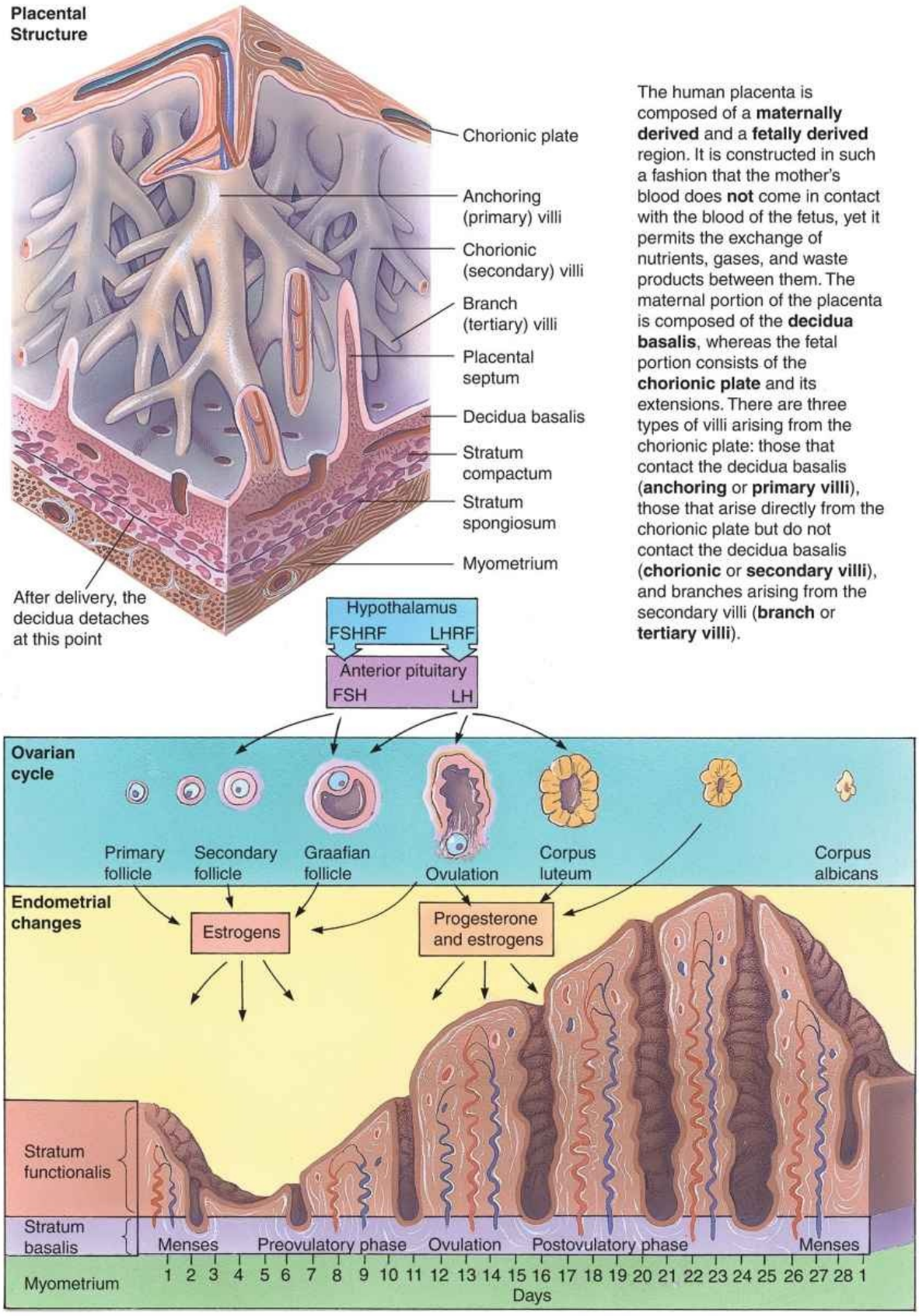

The human placenta is composed of a **maternally derived** and a **fetally derived** region. It is constructed in such a fashion that the mother's blood does **not** come in contact with the blood of the fetus, yet it permits the exchange of nutrients, gases, and waste products between them. The maternal portion of the placenta is composed of the **decidua basalis**, whereas the fetal portion consists of the **chorionic plate** and its extensions. There are three types of villi arising from the chorionic plate: those that contact the decidua basalis (**anchoring** or **primary villi**), those that arise directly from the chorionic plate but do not contact the decidua basalis (**chorionic** or **secondary villi**), and branches arising from the secondary villi (**branch** or **tertiary villi**).

The effects of hypothalamic and adenohypophyseal hormones on the ovarian cortex and uterine endometrium.

PLATE 17-1 Ovary

FIGURE 1 Ovary. Monkey. Plastic section. ×14.

The ovary is subdivided into a **medulla** (Me) and a **cortex** (Co). The medulla houses large **blood vessels** (BV) from which the cortical vascular supply is derived. The cortex of the ovary contains numerous ovarian follicles, most of which are very small (*arrows*); a few maturing follicles have reached the **graafian follicle** (GF) stage. The thick, fibrous connective tissue capsule, **tunica albuginea** (TA), is shown to advantage; the **germinal epithelium** (GE) is evident occasionally. Observe that the **mesovarium** (Mo) not only suspends the ovary but also conveys the vascular supply to the medulla. A region similar to the *boxed area* is presented at a higher magnification in Figure 2.

FIGURE 2 Ovary. Monkey. Plastic section. ×132.

This photomicrograph is a higher magnification of a region similar to the *boxed area* of Figure 1. Observe that the **germinal epithelium** (GE) covers the collagenous capsule, the **tunica albuginea** (TA). This region of the **cortex** (Co) houses numerous **primordial follicles** (PF). Observe that the connective tissue of the ovary is highly cellular and is referred to as the **stroma** (St). *Inset*. **Ovary. Cortex. Monkey. Plastic section.** ×540. The primordial follicle is composed of a **primary oocyte** (PO), whose **nucleus** (N) and **nucleolus** (*arrow*) are evident. Observe the single layer of flat **follicular cells** (FC) surrounding the oocyte. The **tunica albuginea** (TA) and the **germinal epithelium** (GE) are also shown to advantage in this photomicrograph.

FIGURE 3 Primary follicles. Monkey. Plastic section. ×270.

Primary follicles differ from primordial follicles not only in size but also in morphology and number of follicular cells. The unilaminar primary follicle of the *inset* (×270) displays a single layer of **cuboidal follicular cells** (FC) that surround the relatively small **primary oocyte** (PO), whose **nucleus** (N) is clearly

evident. The multilaminar primary follicle displays a **primary oocyte** (PO) that has increased in size. The **follicular cells** (FC) now form a stratified layer around the oocyte, being separated from it by the intervening **zona pellucida** (ZP). The **stroma** (St) is being reorganized around the follicle to form the **theca interna** (TI). Note the presence of a **basement membrane** (BM) between the follicular cells and the theca interna.

FIGURE 4 Secondary follicles. Rabbit. Paraffin section. ×132.

Secondary follicles are very similar to primary multilaminar follicles, the major difference being their larger size. Moreover, the stratification of the **follicular cells** (FC) has increased, displaying more layers, and more important, a **follicular fluid** (FF) begins to appear in the intercellular spaces, which coalesces into several Call-Exner bodies. Note also that the stroma immediately surrounding the follicular cells is rearranged to form a cellular **theca interna** (TI) and a more fibrous **theca externa** (TE).

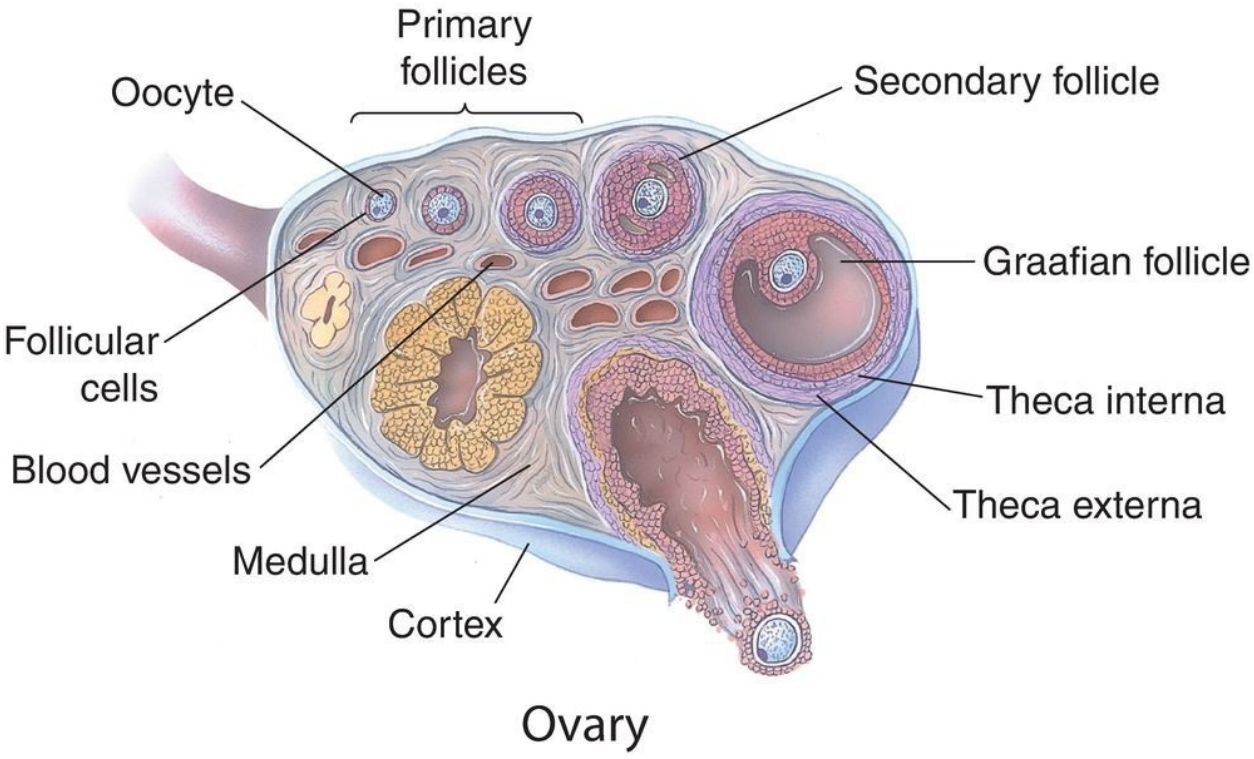

KEY

BM	basement membrane	**GF**	graafian follicle	**St**	stroma
BV	blood vessel	**Me**	medulla	**TA**	tunica albuginea
Co	cortex	**Mo**	mesovarium	**TE**	theca externa
FC	follicular cell	**N**	nucleus	**TI**	theca interna
FF	follicular fluid	**PF**	primordial follicle	**ZP**	zona pellucida
GE	germinal epithelium	**PO**	primary oocyte		

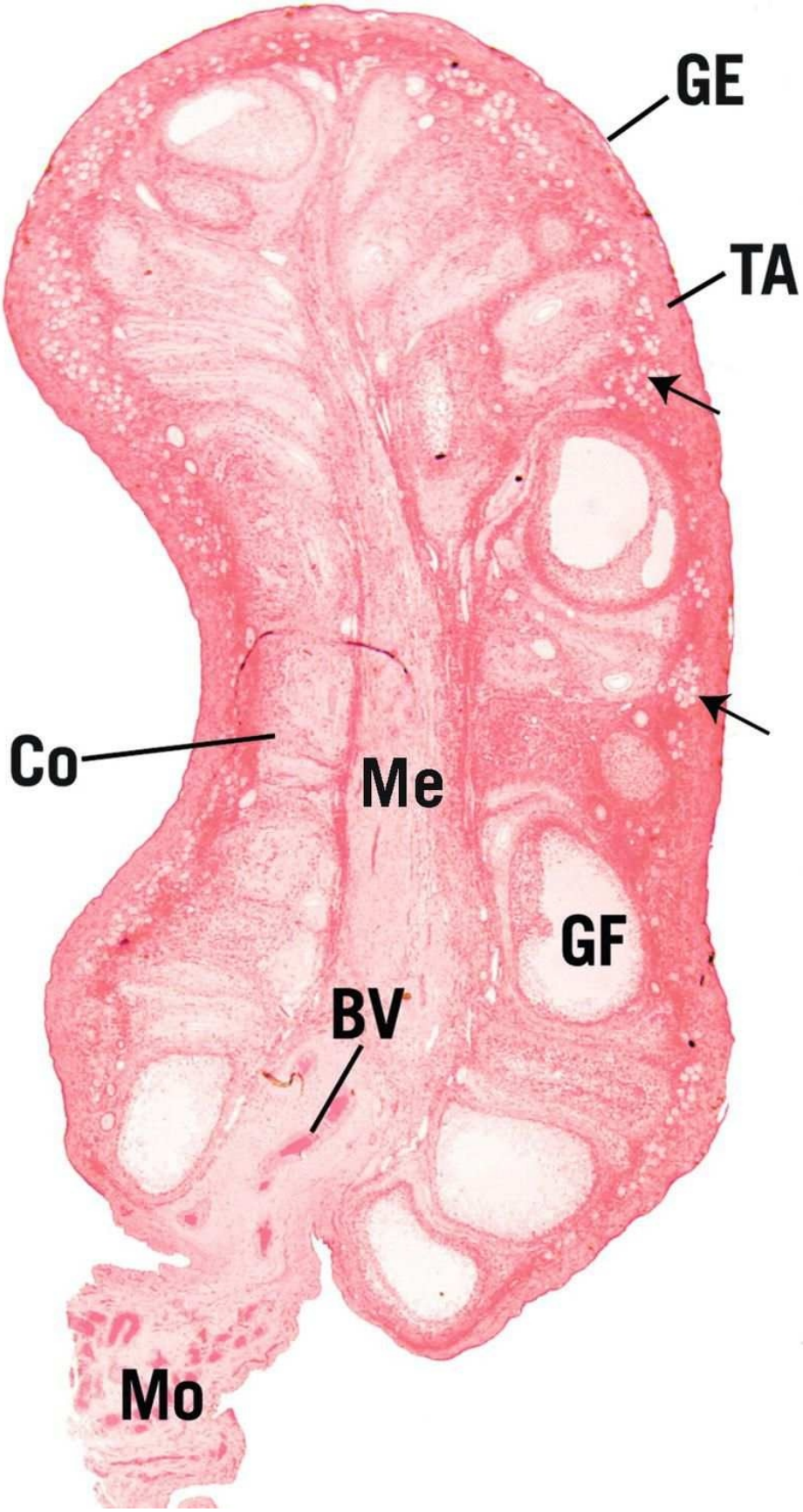
GE
TA
Co
Me
GF
BV
Mo

FIGURE 1

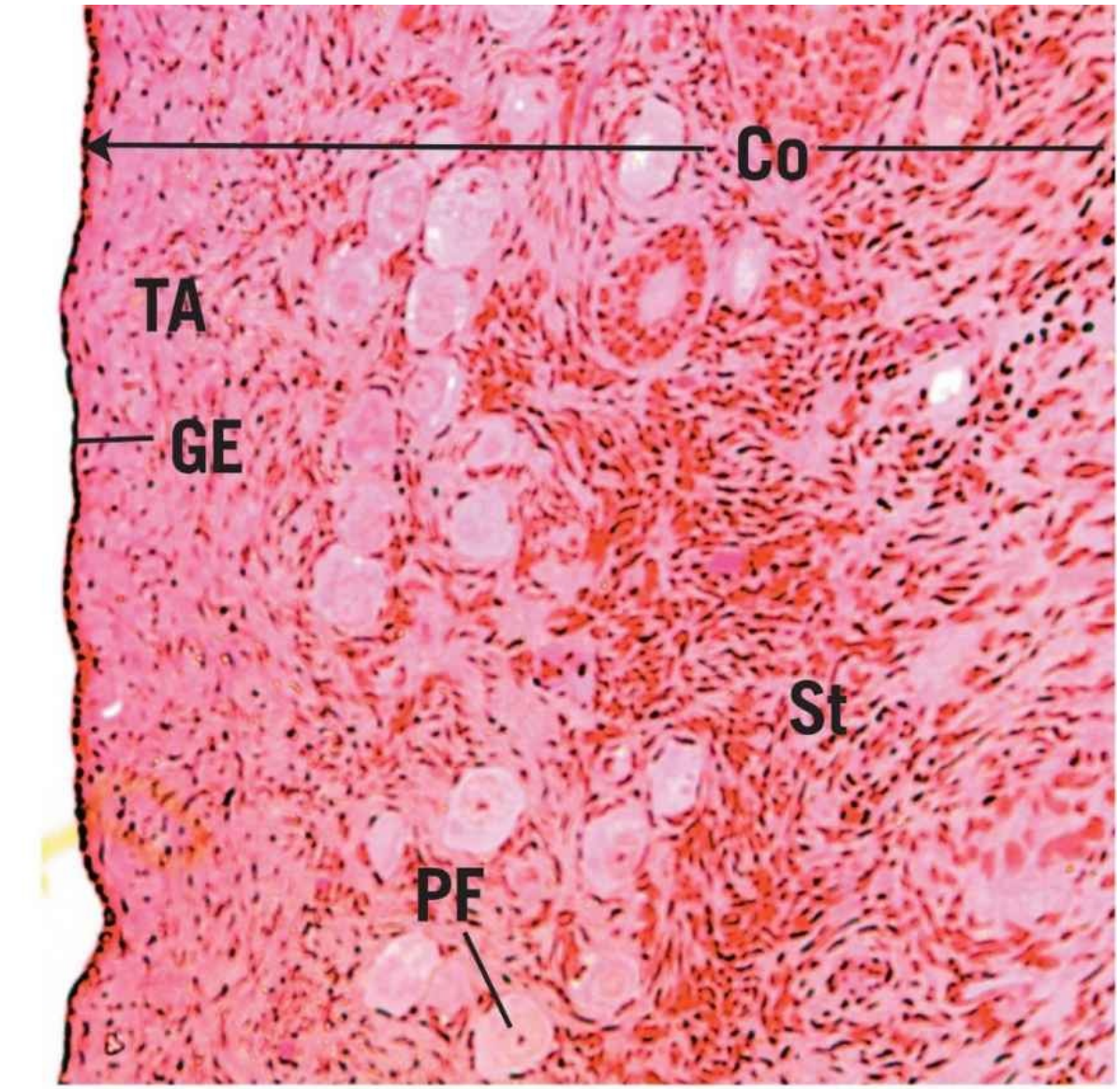
Co
TA
GE
St
PF

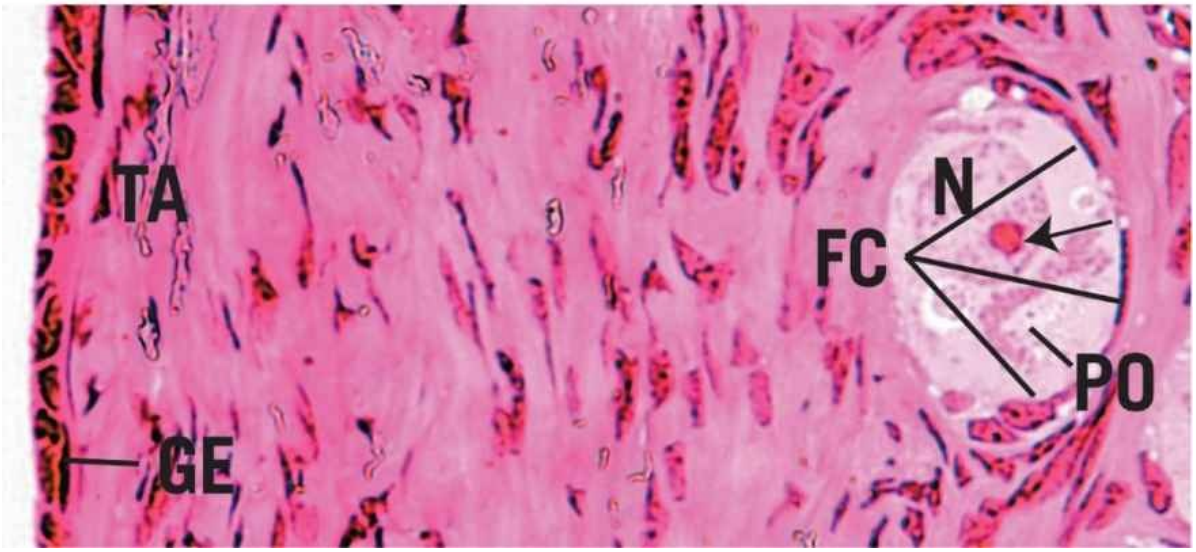
TA
N
FC
PO
GE

FIGURE 2

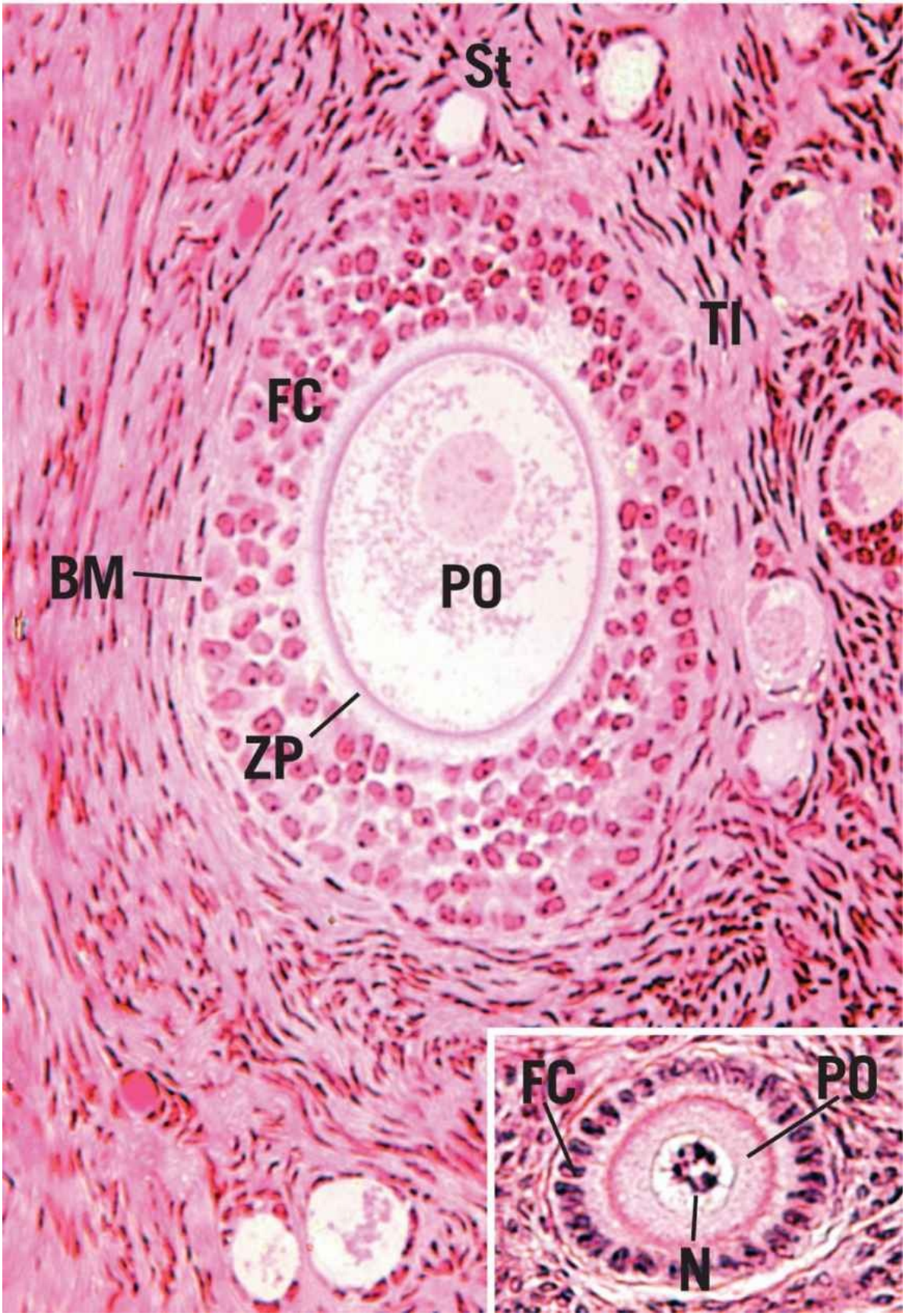
St
TI
FC
BM
PO
ZP
FC
PO
N

FIGURE 3

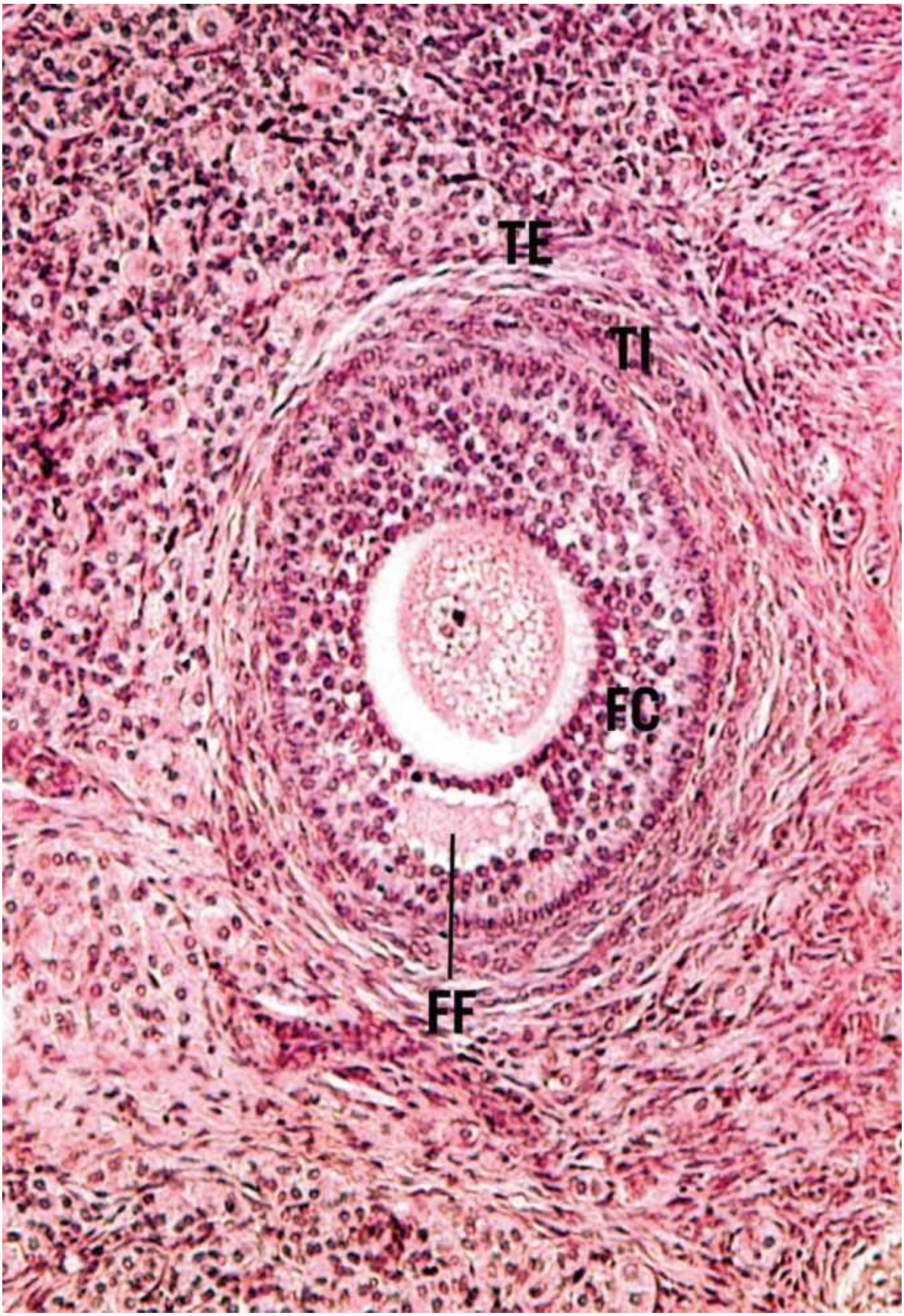
TE
TI
FC
FF

FIGURE 4

PLATE 17-2 Ovary and Corpus Luteum

FIGURE 1 Graafian follicle. Paraffin section. ×132.

The graafian follicle is the most mature of all ovarian follicles and is ready to release its primary oocyte in the process of ovulation. The **follicular fluid** (FL) fills a single chamber, the antrum, which is surrounded by a wall of granulosa (follicular) cells known as the **membrana granulosa** (MG). Some of the granulosa cells, which surround the **primary oocyte** (PO), jut into the antrum as the **cumulus oophorus** (CO). Observe the **basal membrane** (BM), which separates the granulosa cells from the **theca interna** (TI). The fibrous **theca externa** (TE) merges almost imperceptibly with the surrounding stroma. The *boxed area* is presented at a higher magnification in Figure 2.

FIGURE 2 Graafian follicle. Cumulus oophorus. Paraffin section. ×270.

This photomicrograph is a higher magnification of the *boxed area* of Figure 1. Observe that the cumulus oophorus houses the **primary oocyte** (PO), whose **nucleus** (N) is just visible in this section. The **zona pellucida** (ZP) surrounds the oocyte, and processes (*arrows*) of the surrounding follicular cells extend into this acellular region. The single layer of follicular cells appears to radiate as a crown at the periphery of the primary oocyte and is referred to as the **corona radiata** (CR). Note the **basement membrane** (BM), as well as the **theca interna** (TI) and the **theca externa** (TE).

FIGURE 3 Corpus luteum. Human. Paraffin section. ×14.

Subsequent to ovulation, the graafian follicle becomes modified to form a temporary structure, the corpus hemorrhagicum, which will become the corpus luteum. The cells constituting the membrana granulosa enlarge, become

vesicular in appearance, and are referred to as **granulosa lutein cells** (GL), which become folded; the spaces between the folds are occupied by connective tissue elements, blood vessels, and cells of the theca interna (*arrows*). These theca interna cells also enlarge, become glandular, and are referred to as the theca lutein cells. The remnants of the antrum are filled with fibrin and serous exudate that will be replaced by connective tissue elements. A region similar to the *boxed area* is presented at a higher magnification in Figure 4.

FIGURE 4 Corpus luteum. Human. Paraffin section. ×132.

This photomicrograph is a higher magnification of a region similar to the *boxed area* of Figure 3. The **granulosa lutein cells** (GL) of the corpus luteum are easily distinguished from the **connective tissue** (CT) elements, since the former display round **nuclei** (N), mostly in the center of large round cells. The center of the field is occupied by a fold, housing **theca lutein cells** (TL) amid numerous **connective tissue** (CT) and **vascular** (BV) elements. A region similar to the *boxed area* is presented at a higher magnification in Figure 1 of the next plate.

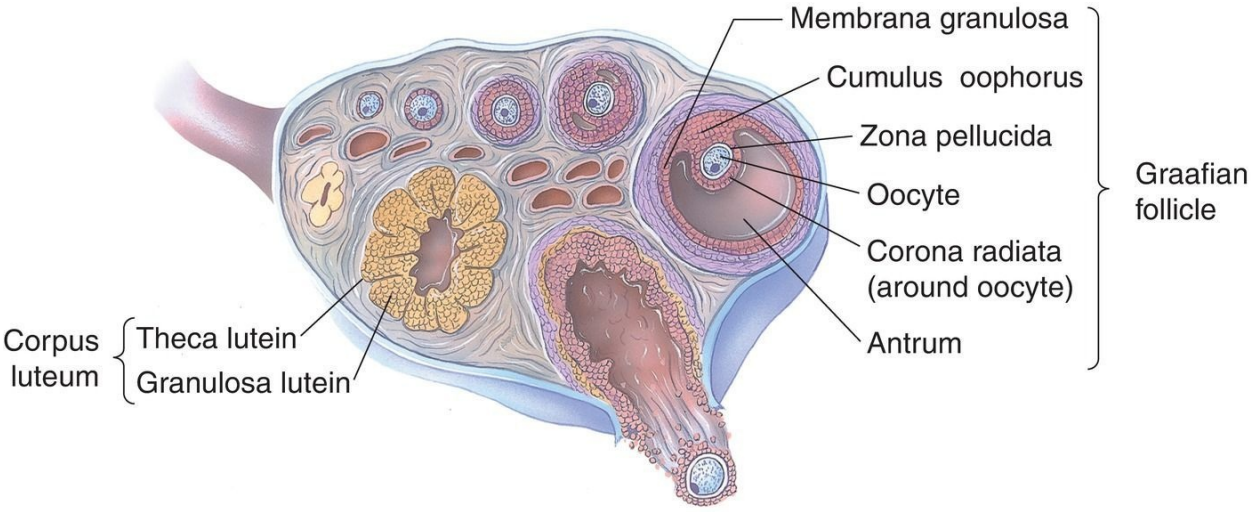

Ovary

KEY

BM	basement membrane	**FL**	follicular fluid	**TE**	theca externa
BV	vascular elements	**GL**	granulosa lutein cells	**TI**	theca interna
CO	cumulus oophorus	**MG**	membrana granulosa	**TL**	theca lutein cells
CR	corona radiata	**N**	nucleus	**ZP**	zona pellucida
CT	connective tissue	**PO**	primary oocyte		

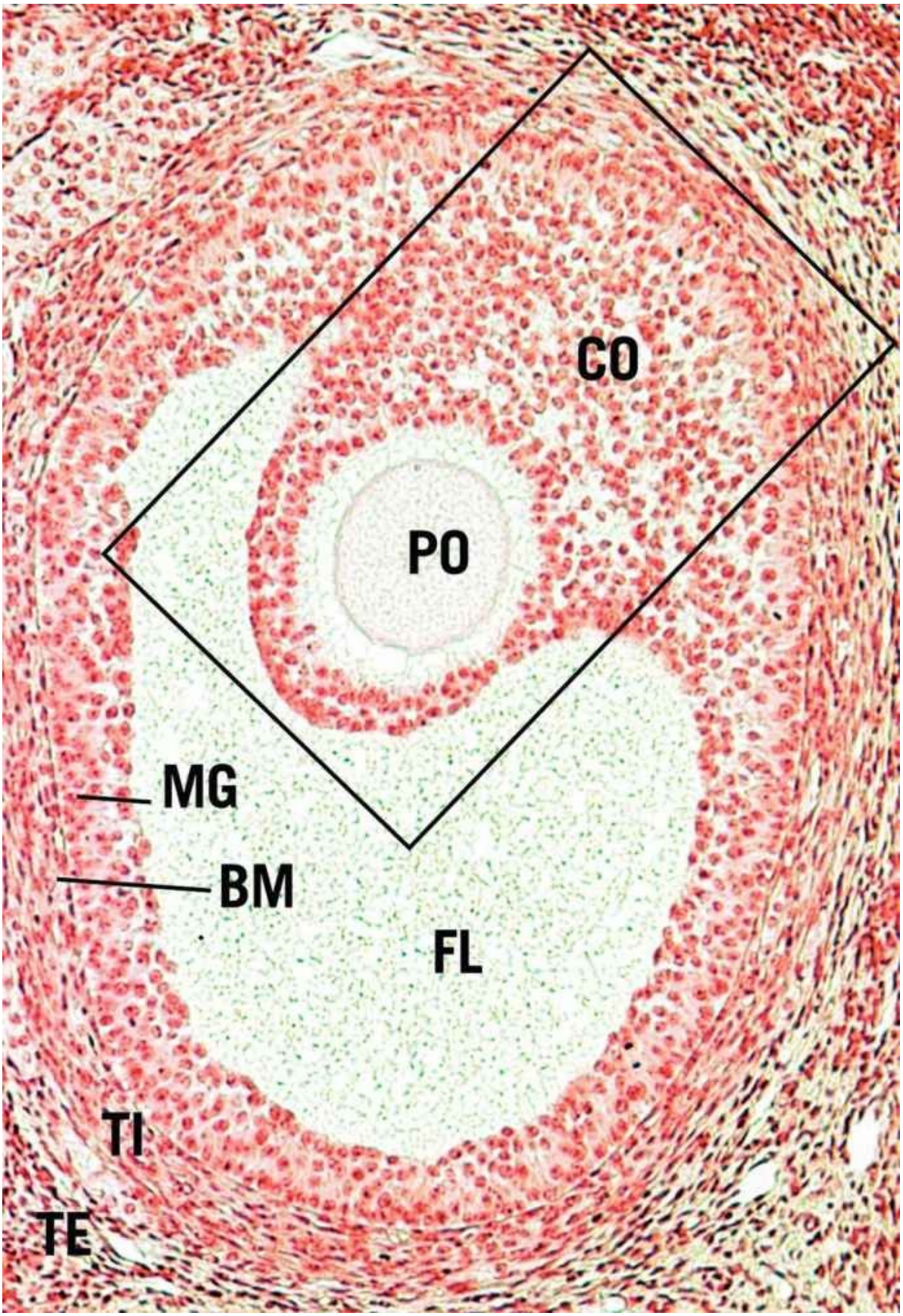
CO
PO
MG
BM
FL
TI
TE

FIGURE 1

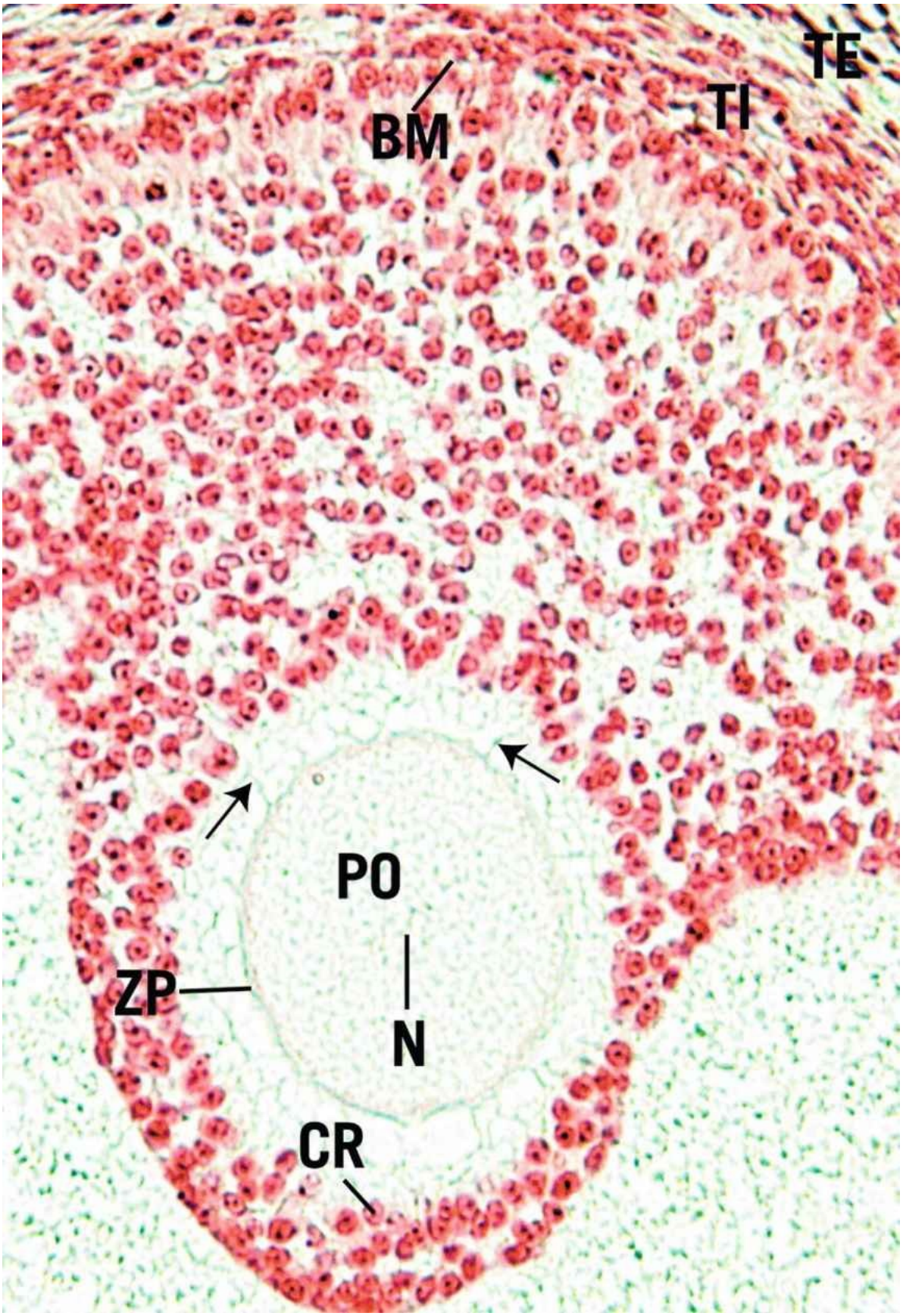
TE
TI
BM
PO
ZP
N
CR

FIGURE 2

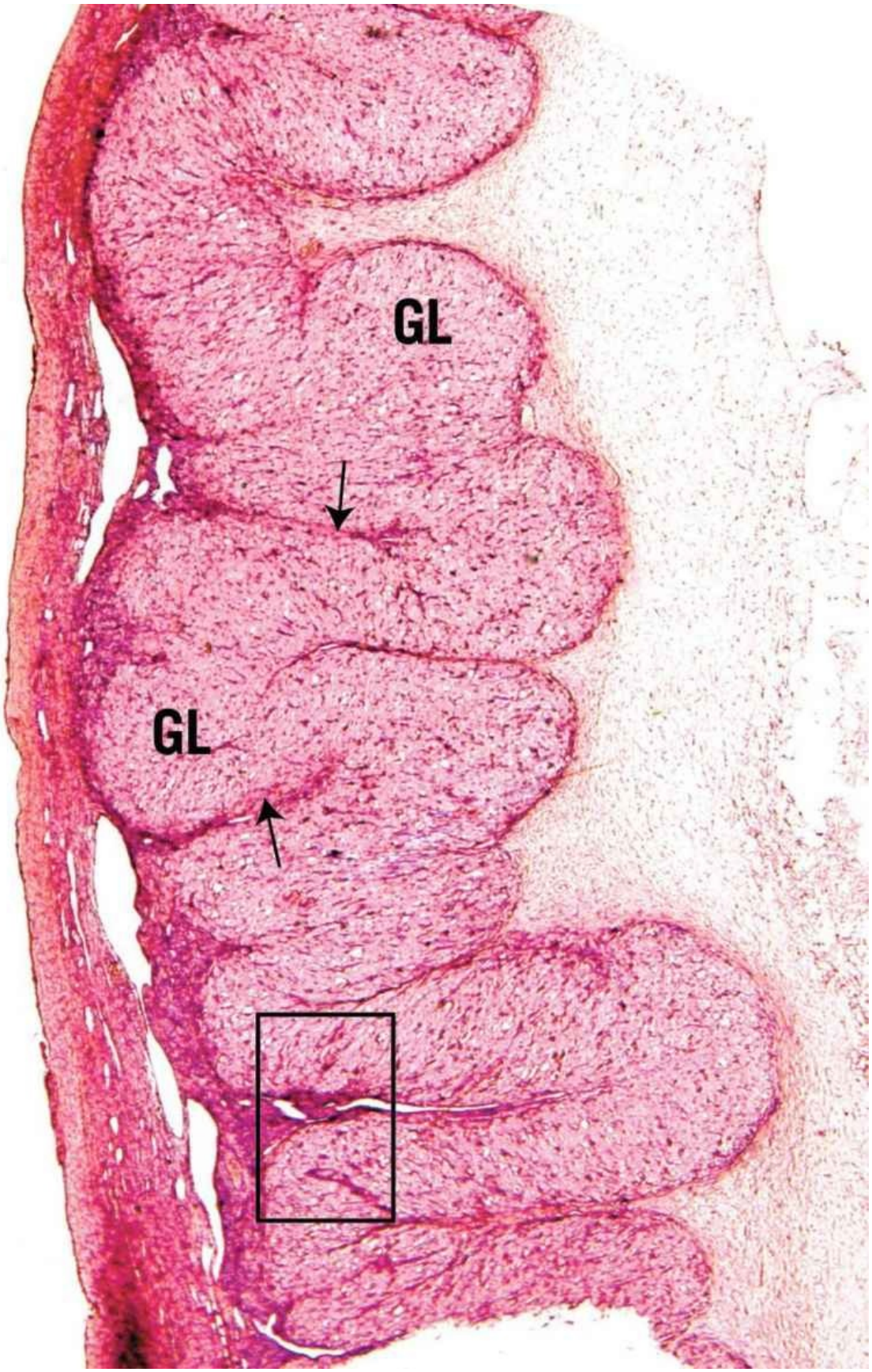
GL
GL

FIGURE 3

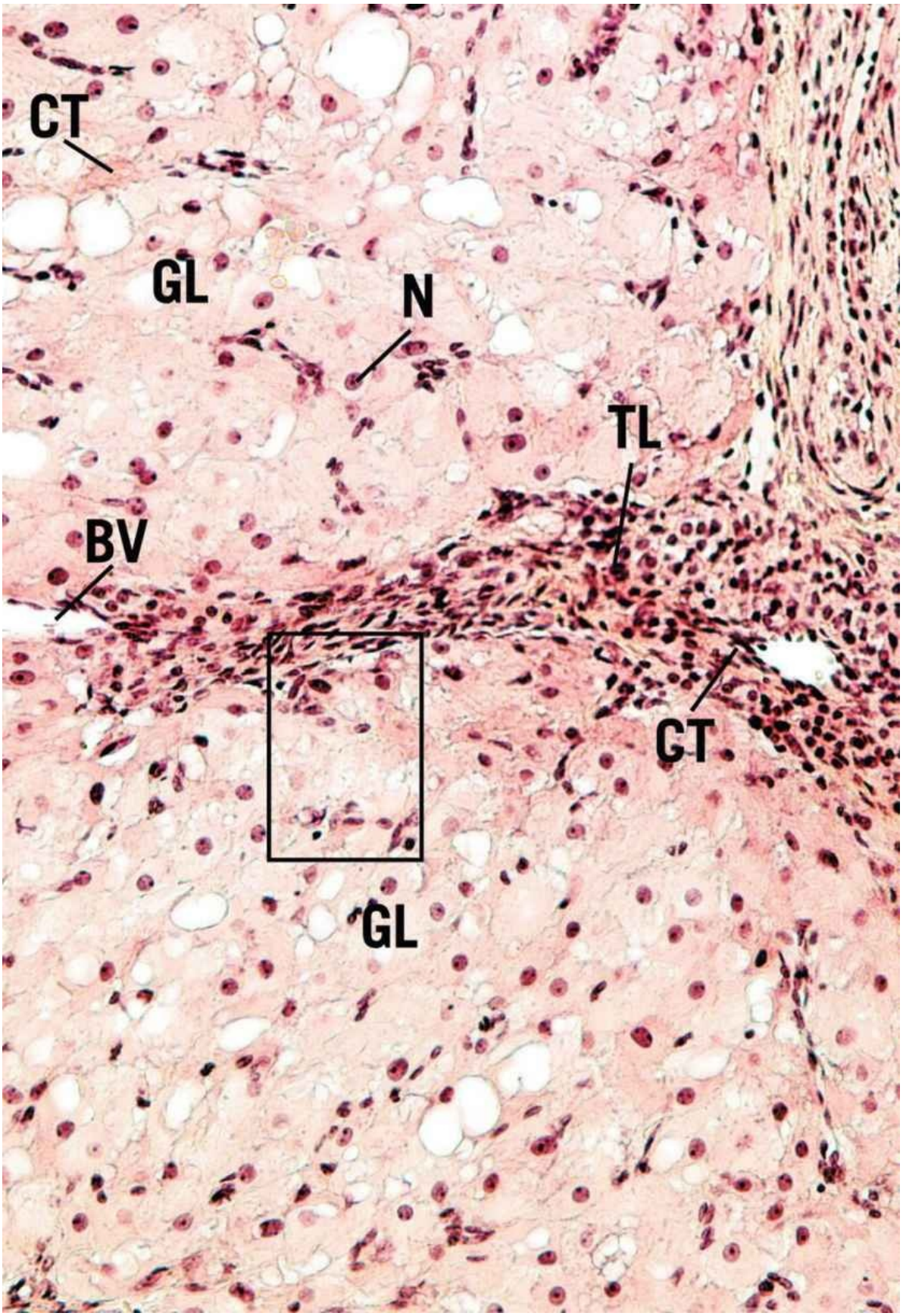
CT
GL
N
TL
BV
CT
GL

FIGURE 4

PLATE 17-3 Ovary and Oviduct

FIGURE 1 Corpus luteum. Human. Paraffin section. ×540.

This photomicrograph is similar to the *boxed area* of Figure 4 of the previous plate. Observe the large **granulosa lutein cells** (GL), whose cytoplasm appears vesicular, representing the spaces occupied by lipids in the living tissue. Note that the **nuclei** (N) of these cells are farther away from each other than the nuclei of the smaller **theca lutein cells** (TL), which also appear to be darker staining (*arrowheads*). The flattened nuclei (*arrows*) belong to various connective tissue cells.

FIGURE 2 Corpus albicans. Human. Paraffin section. ×132.

As the corpus luteum involutes, its cellular elements degenerate and undergo autolysis. The corpus luteum becomes invaded by macrophages that phagocytose the dead cells, leaving behind relatively acellular **fibrous tissue** (FT). The previously rich **vascular supply** (BV) also regressed, and the entire corpus albicans appears pale in comparison to the relatively dark staining of the surrounding ovarian **stroma** (St). The corpus albicans will regress until it becomes a small scar on the surface of the ovary.

FIGURE 3 Oviduct. x.s. Human. Paraffin section. ×14.

The oviduct, also referred to as the fallopian or uterine tube, extends from the ovary to the uterine cavity. It is suspended from the body wall by the **broad ligament** (BL), which conveys a rich **vascular supply** (BV) to the **serosa** (S) of the oviduct. The thick **muscularis** (M) is composed of ill-defined inner circular and outer longitudinal muscle layers. The **mucosa** (Mu) is thrown into longitudinal folds, which are so highly exaggerated in the infundibulum and ampulla that they subdivide the **lumen** (L) into labyrinthine spaces. A region

similar to the *boxed area* is presented at a higher magnification in Figure 4.

FIGURE 4 Oviduct. x.s. Monkey. Plastic section. ×132.

This photomicrograph is a higher magnification of a region similar to the *boxed area* of Figure 3. The entire thickness of the wall of the oviduct displays its **vascular** (BV) **serosa** (S) that envelops the thick muscularis, whose **outer longitudinal** (OL) and **inner circular** (IC) layers are not very well delineated. The **mucosa** (Mu) is highly folded and is lined by a simple columnar **epithelium** (Ep). The loose connective tissue of the **lamina propria** (LP) is richly vascularized (*arrows*). The *boxed area* is presented in a higher magnification in Figure 1 in the following plate.

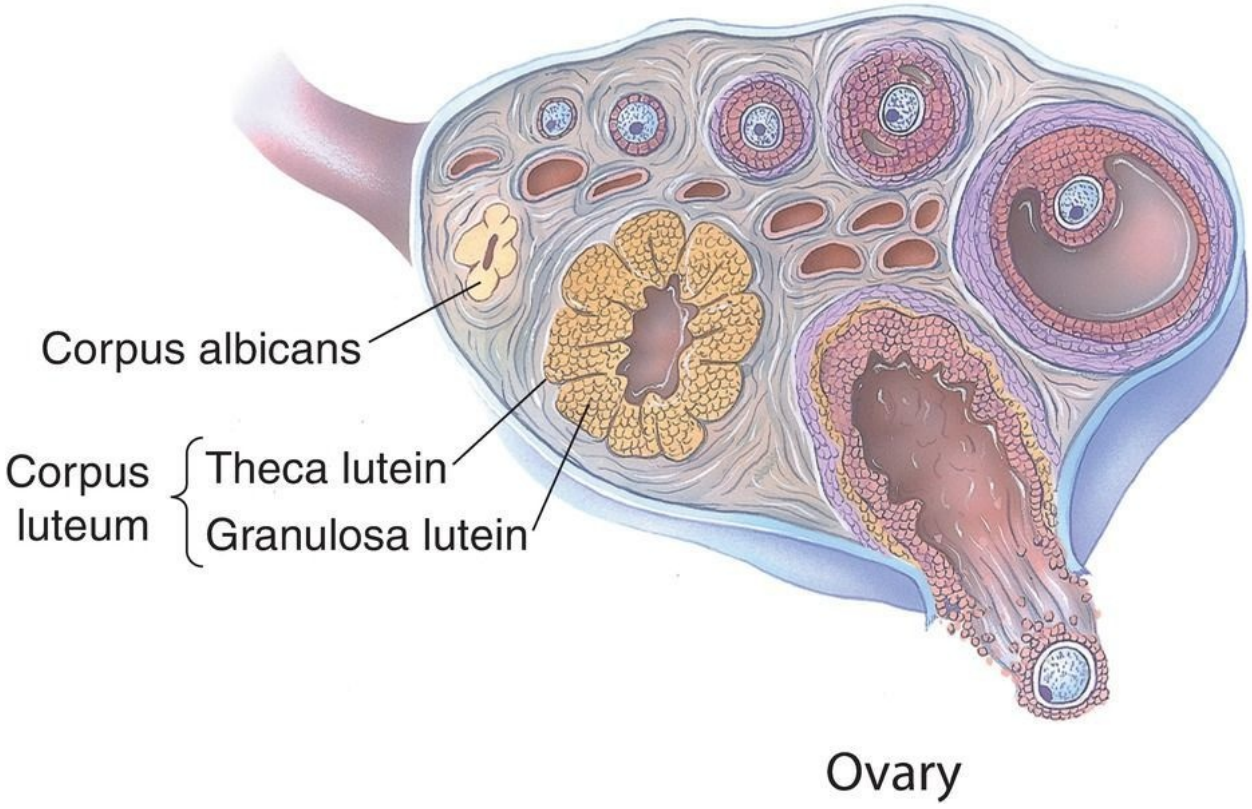

KEY

BL	broad ligament	**IC**	inner circular muscle	**N**	nucleus
BV	vascular supply	**L**	lumen	**OL**	outer longitudinal muscle
Ep	epithelium	**LP**	lamina propria	**S**	serosa
FT	fibrous tissue	**M**	muscularis	**St**	stroma
GL	granulosa lutein cell	**Mu**	mucosa	**TL**	theca lutein cell

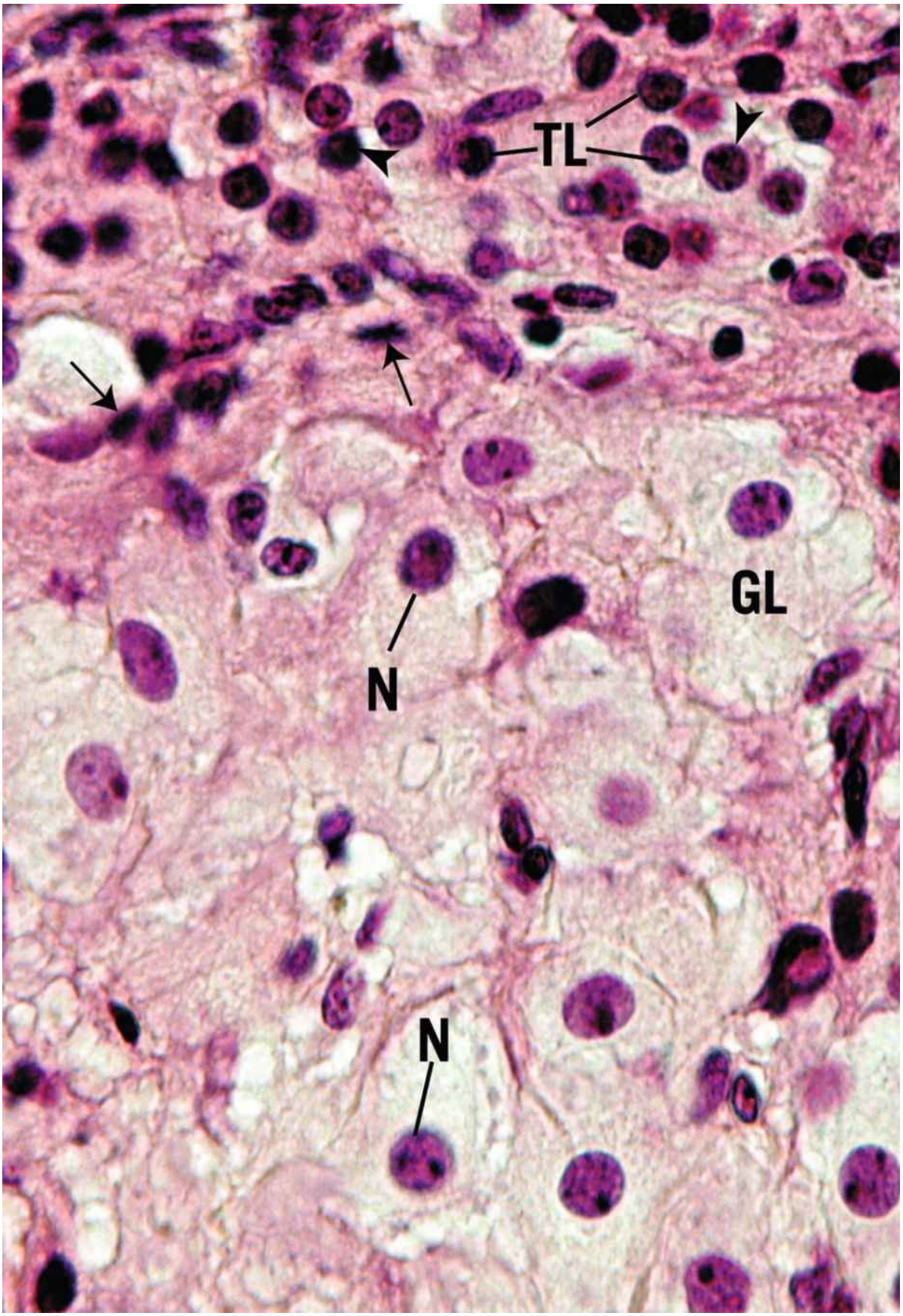
TL
GL
N
N

FIGURE 1

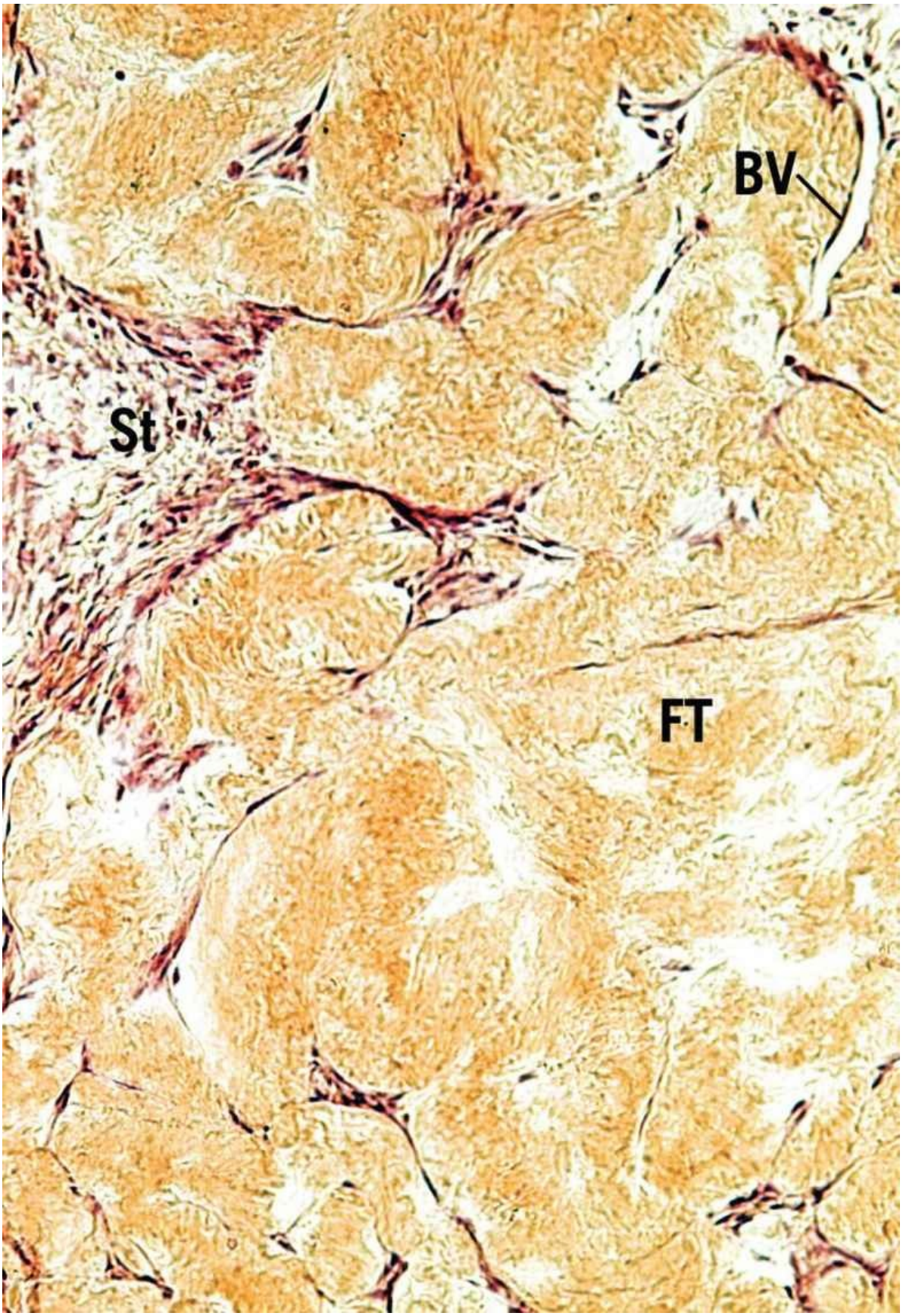
BV
St
FT

FIGURE 2

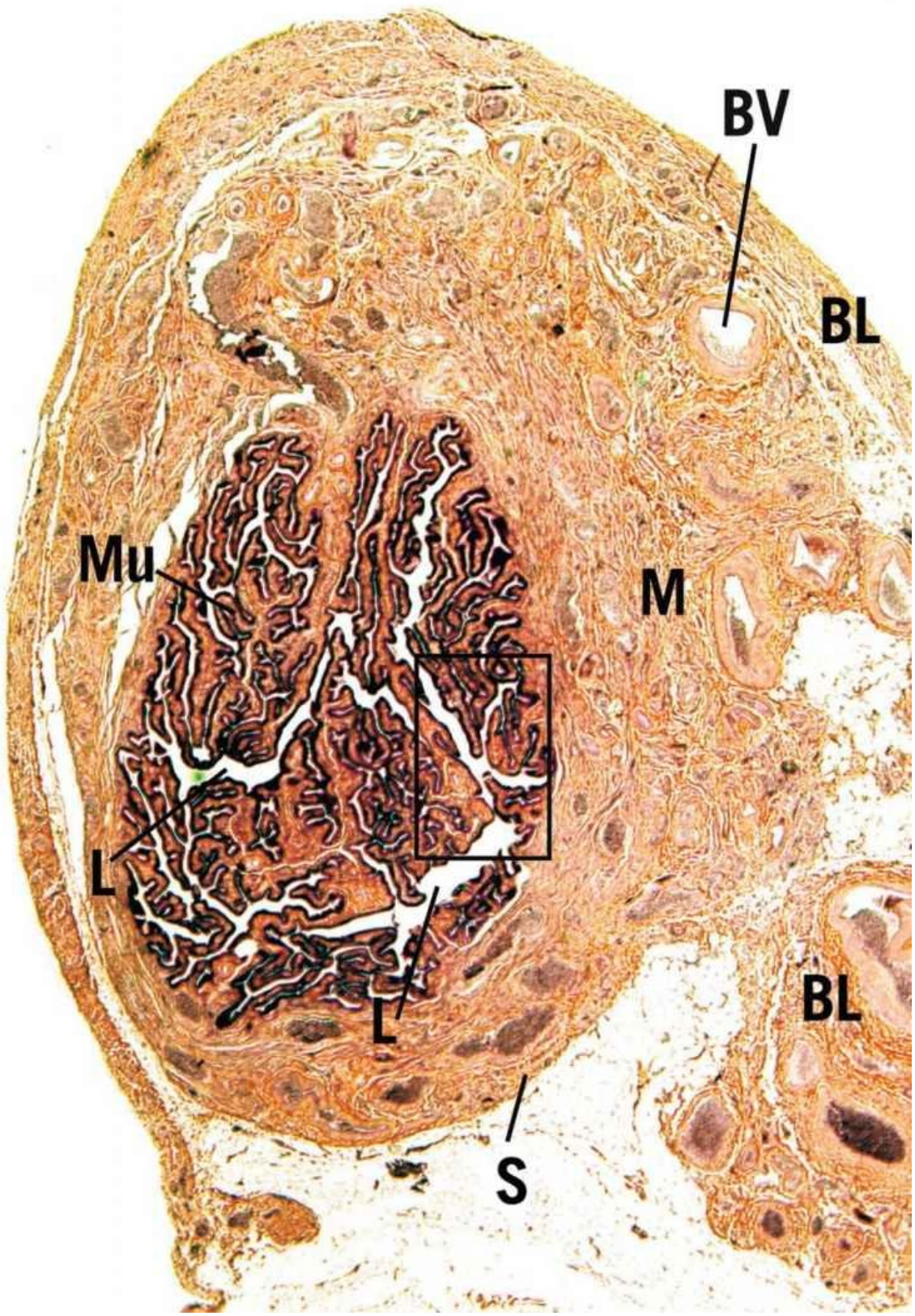
BV
BL
Mu
M
L
L
BL
S

FIGURE 3

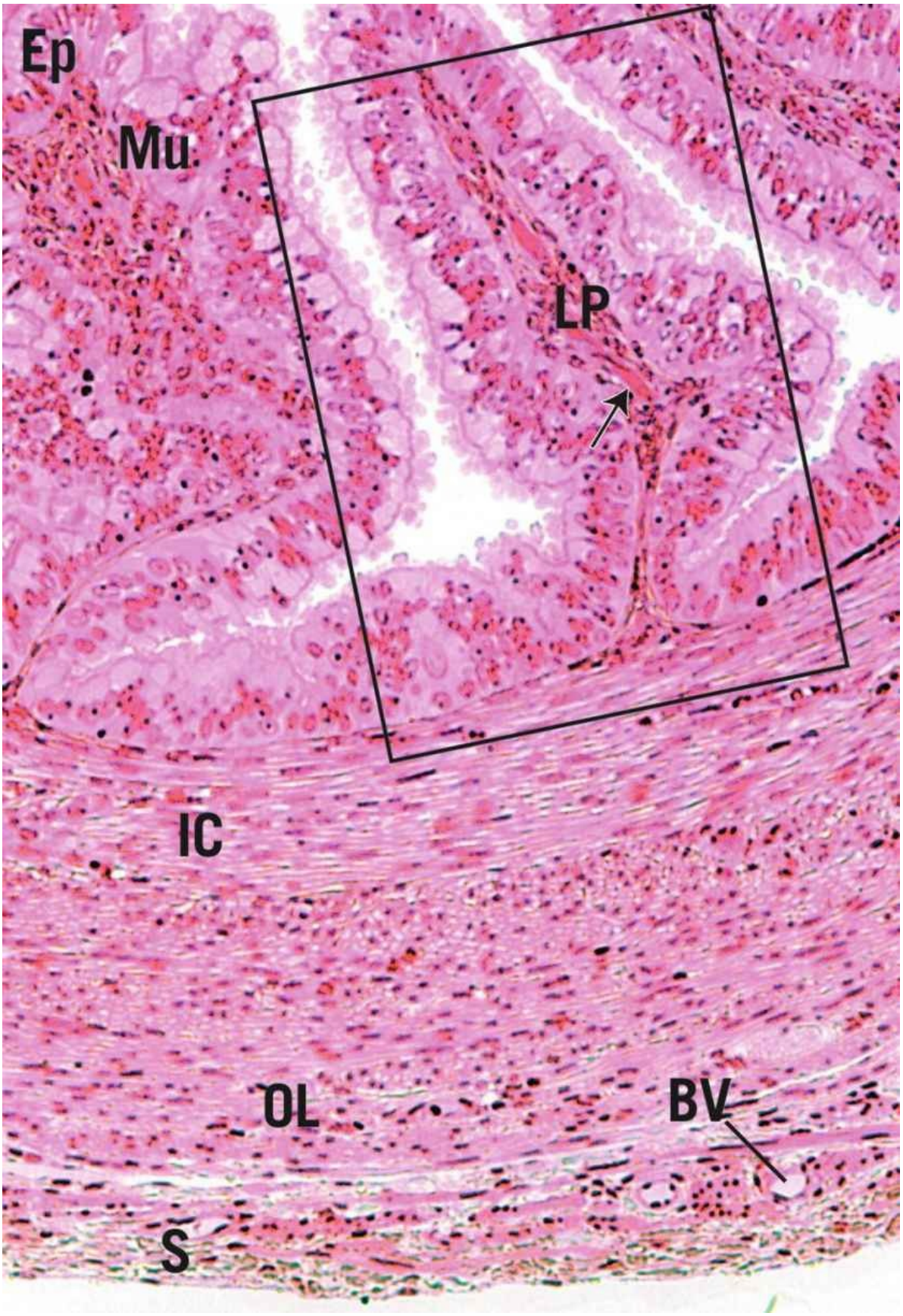
Ep
Mu
LP
IC
OL
BV
S

FIGURE 4

PLATE 17-4 Oviduct, Light and Electron Microscopy

FIGURE 1 Oviduct. x.s. Monkey. Plastic section. ×270.

This photomicrograph is a higher magnification of the *boxed area* of Figure 4 of the previous plate. Observe the **inner circular muscle** (IC) layer of the muscularis. The **lamina propria** (LP) is very narrow in this region (*arrows*) but presents longitudinal epithelially lined folds. The core of these folds is composed of a **vascular** (BV), loose, but highly cellular **connective tissue** (CT). The simple columnar **epithelium** (Ep) lines the labyrinthine **lumen** (L) of the oviduct. A region similar to the *boxed area* is presented at a higher magnification in Figure 2.

FIGURE 2 Oviduct. x.s. Monkey. Plastic section. ×540.

This photomicrograph is a higher magnification of a region similar to the *boxed area* of Figure 1. The **lamina propria** (LP) is a highly cellular, loose connective tissue that is richly **vascularized.** The **basal membrane** (BM) separating the connective tissue from the epithelial lining is clearly evident. Note that the epithelium is composed of two different cell types, a thinner **peg cell** (PC), which bears no cilia but whose apical extent bulges above the ciliated cells. These bulges (*arrowheads*) contain nutritive materials that nourish gametes. The second cell type of the oviduct epithelium is a **ciliated cell** (CC), whose cilia move in unison with those of neighboring cells, propelling the nutrient material toward the uterine lumen.

FIGURE 3 Oviduct epithelium. Human. Electron microscopy. ×4,553.

The human oviduct at midcycle (day 14) presents two types of epithelial cells, the **peg cell** (PC) and the **ciliated cell** (CC). The former are secretory cells, as

indicated by their extensive **Golgi apparatus** (GA) situated in the region of the cell apical to the **nucleus** (N). Observe the electron-dense secretory products (*arrows*) in the expanded, apical free ends of these cells. Note also that some ciliated cells display large accumulations of **glycogen** (Gl) at either pole of the nucleus. (From Verhage H, Bareither M, Jaffe R, Akbar M. Cyclic changes in ciliation, secretion and cell height of the oviductal epithelium in women. Am J Anat 1979;156:505–522.)

KEY

BV	vascular elements	**Ep**	epithelium	**L**	lumen
BM	basal membrane	**GA**	Golgi apparatus	**LP**	lamina propria
CC	ciliated cell	**Gl**	glycogen	**N**	nucleus
CT	connective tissue	**IC**	inner circular muscle	**PC**	peg cell

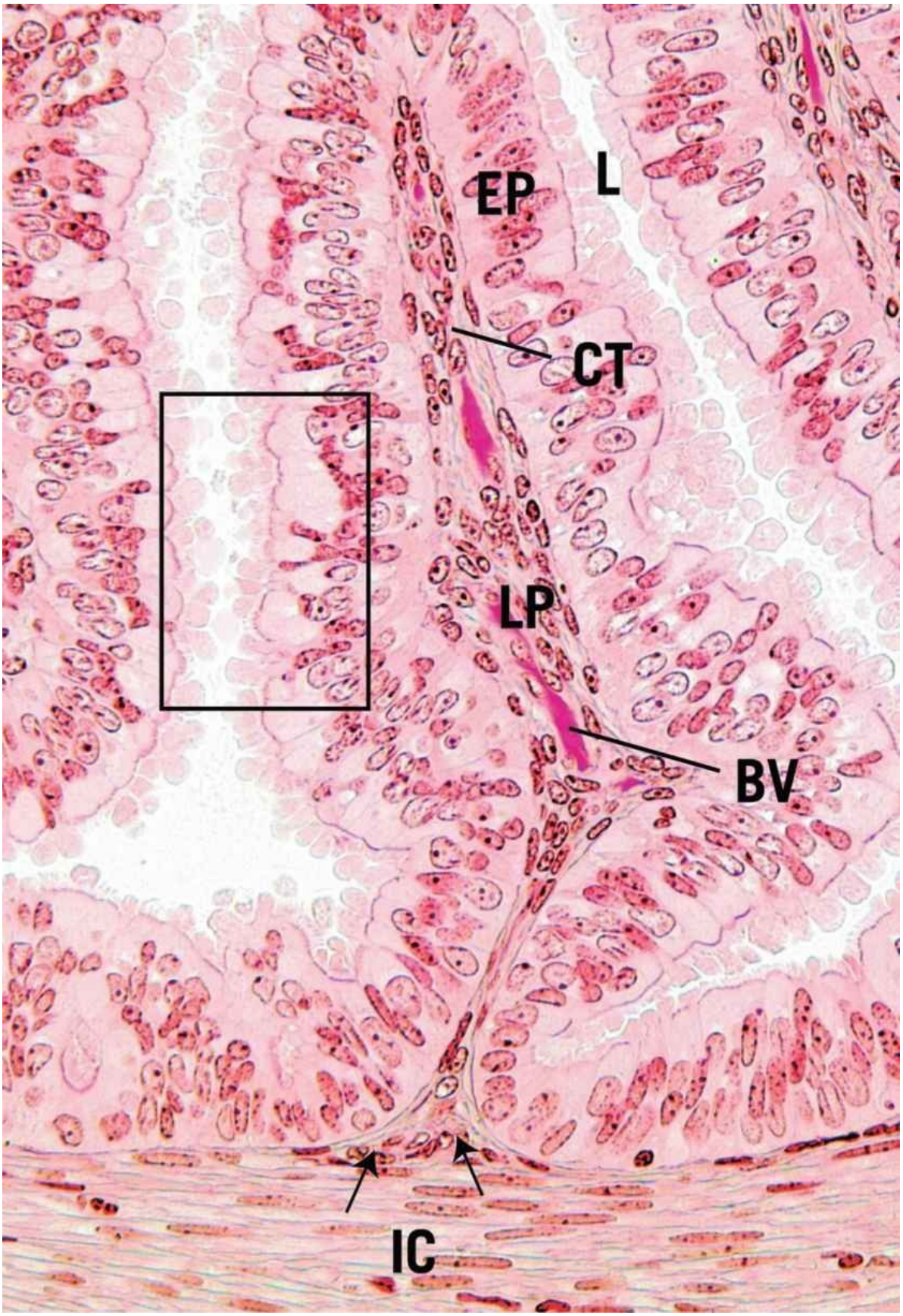
EP
L
CT
LP
BV
IC

FIGURE 1

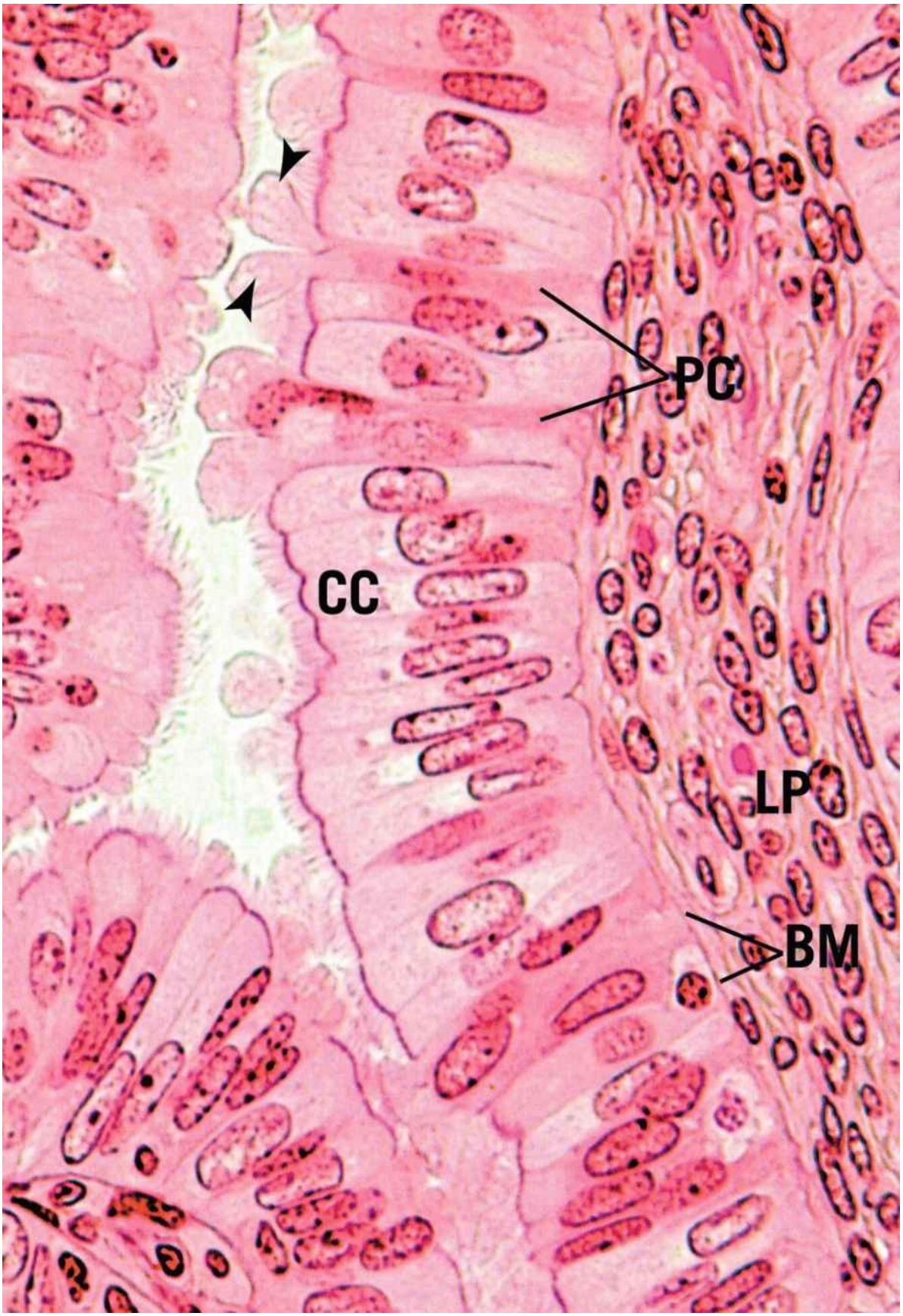
PC
CC
LP
BM

FIGURE 2

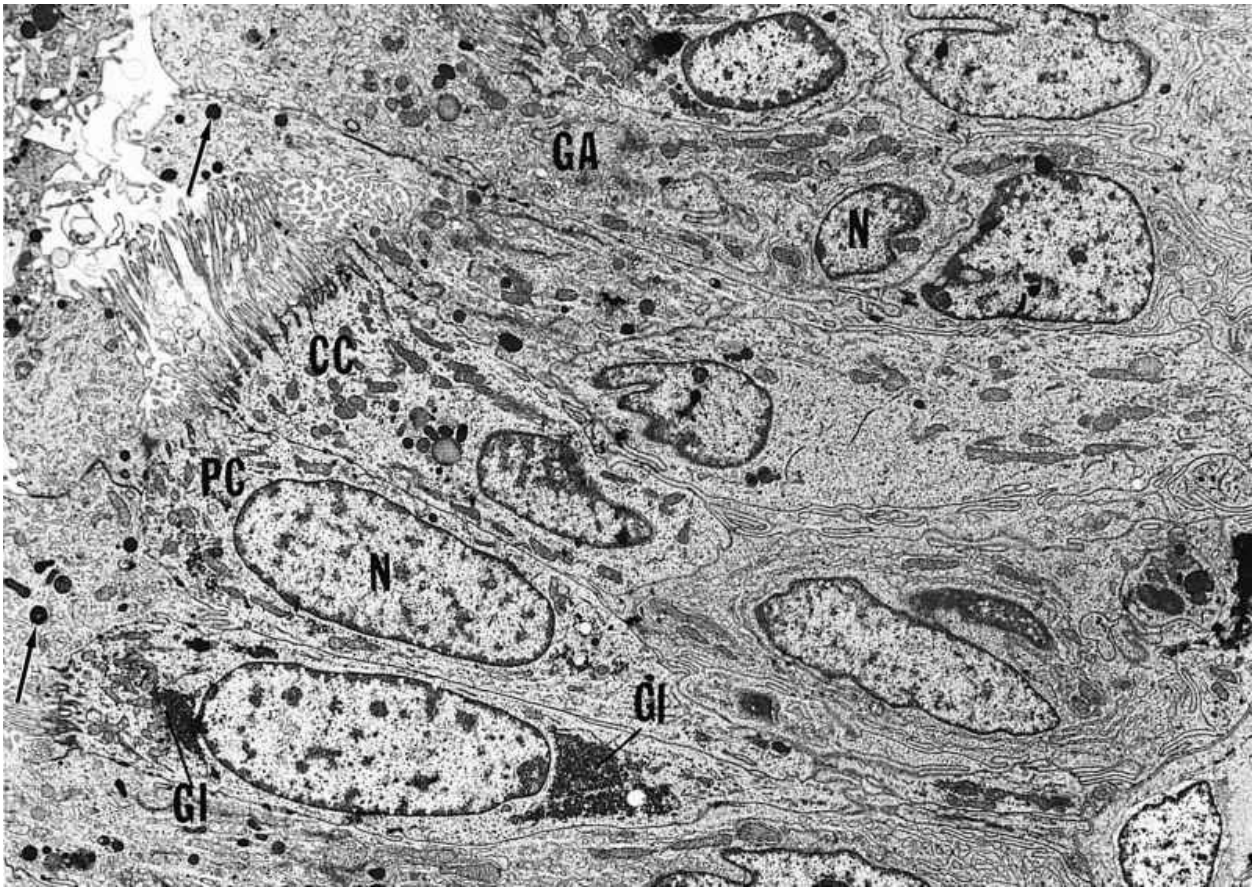

FIGURE 3

PLATE 17-5 Uterus

FIGURE 1 Uterus. Follicular phase. Human. Paraffin section. ×14.

The uterus is a thick-walled organ whose wall consists of three layers. The external serosa (or in certain regions, adventitia) is unremarkable and is not presented in this photomicrograph. The thick **myometrium** (My) is composed of smooth muscle, subdivided into three poorly delineated layers: **outer longitudinal** (OL), **middle circular** (MC), and **inner longitudinal** (IL). The **endometrium** (En) is subdivided into a **basal layer** (B) and a **functional layer**

(F). The functional layer varies in thickness and constitution and passes through a sequence of phases during the menstrual cycle. Note that the functional layer is in the process of being built up and that the forming **glands** (GL) are straight. The deeper aspects of some of these glands display branching (*arrow*). The *boxed area* is presented at a higher magnification in Figure 2.

FIGURE 2 Uterus. Follicular phase. Human. Paraffin section. ×132.

This photomicrograph is a higher magnification of the *boxed area* of Figure 1. Note that the **functional layer** (F) of the endometrium is lined by a simple columnar **epithelium** (Ep) that is displaying mitotic activity (*arrows*). The forming **glands** (GL) also consist of a simple columnar **epithelium** (Ep) whose cells are actively dividing. The **stroma** (St) is highly cellular, as evidenced by the numerous connective tissue cell nuclei visible in this field. Note also the rich **vascular supply** (BV) of the endometrial stroma.

FIGURE 3 Uterus. Luteal phase. Human. Paraffin section. ×14.

The **myometrium** (My) of the uterus remains constant during the various endometrial phases. Observe its three layers, noting especially that the middle circular layer of smooth muscle is richly vascularized and is therefore frequently referred to as the **stratum vasculare** (SV). The **endometrium** (En) is richly endowed with **glands** (GL) that become highly tortuous in anticipation of the blastocyst that will be nourished by secretions of these glands subsequent to implantation. A region similar to the *boxed area* is presented at a higher magnification in Figure 4.

FIGURE 4 Uterus. Early luteal phase. Human. Paraffin section. ×132.

This photomicrograph is a higher magnification of a region similar to the *boxed area* of Figure 3. The functional layer of the endometrium is covered by a simple columnar **epithelium** (Ep), separating the endometrial **stroma** (St) from the uterine **lumen** (L). Note that the **glands** (GL), also composed of simple

columnar epithelium, are more abundant than those in the follicular phase (Figure 2, above). Observe also that these glands appear more tortuous and are dilated and their lumina contain a slight amount of secretory product (*arrow*).

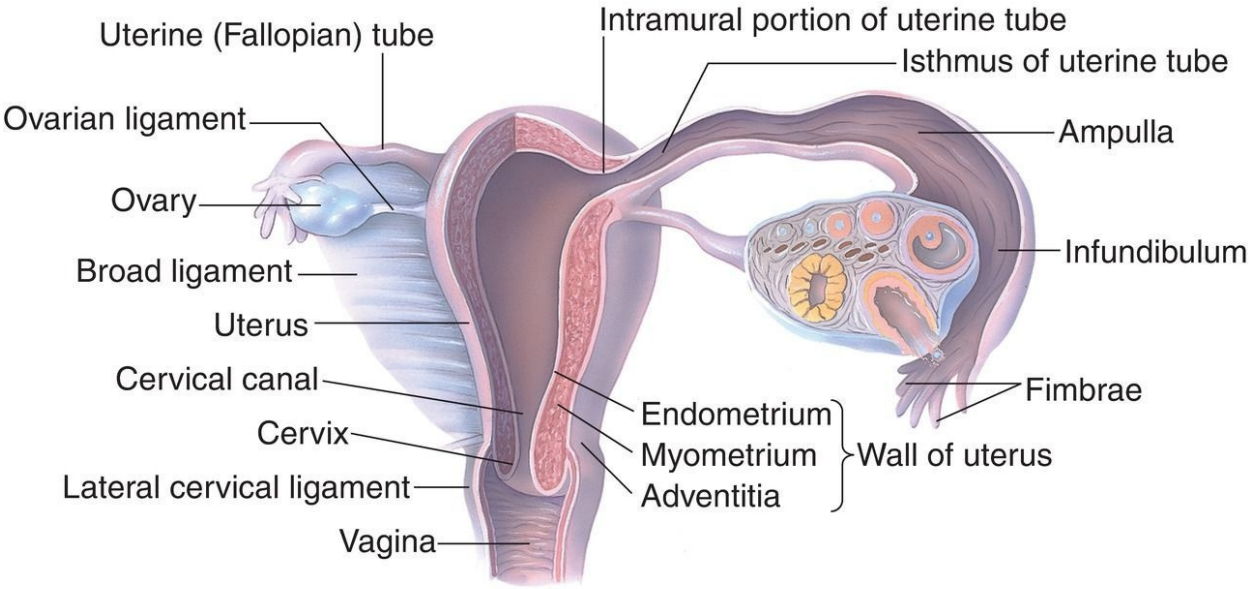

Female reproductive system

KEY

B	basal layer	**GL**	gland	**My**	myometrium
BV	vascular supply	**IL**	inner longitudinal muscle	**OL**	outer longitudinal muscle
En	endometrium	**L**	lumen	**St**	stroma
Ep	epithelium	**MC**	middle circular muscle	**SV**	stratum vasculare
F	functional layer				

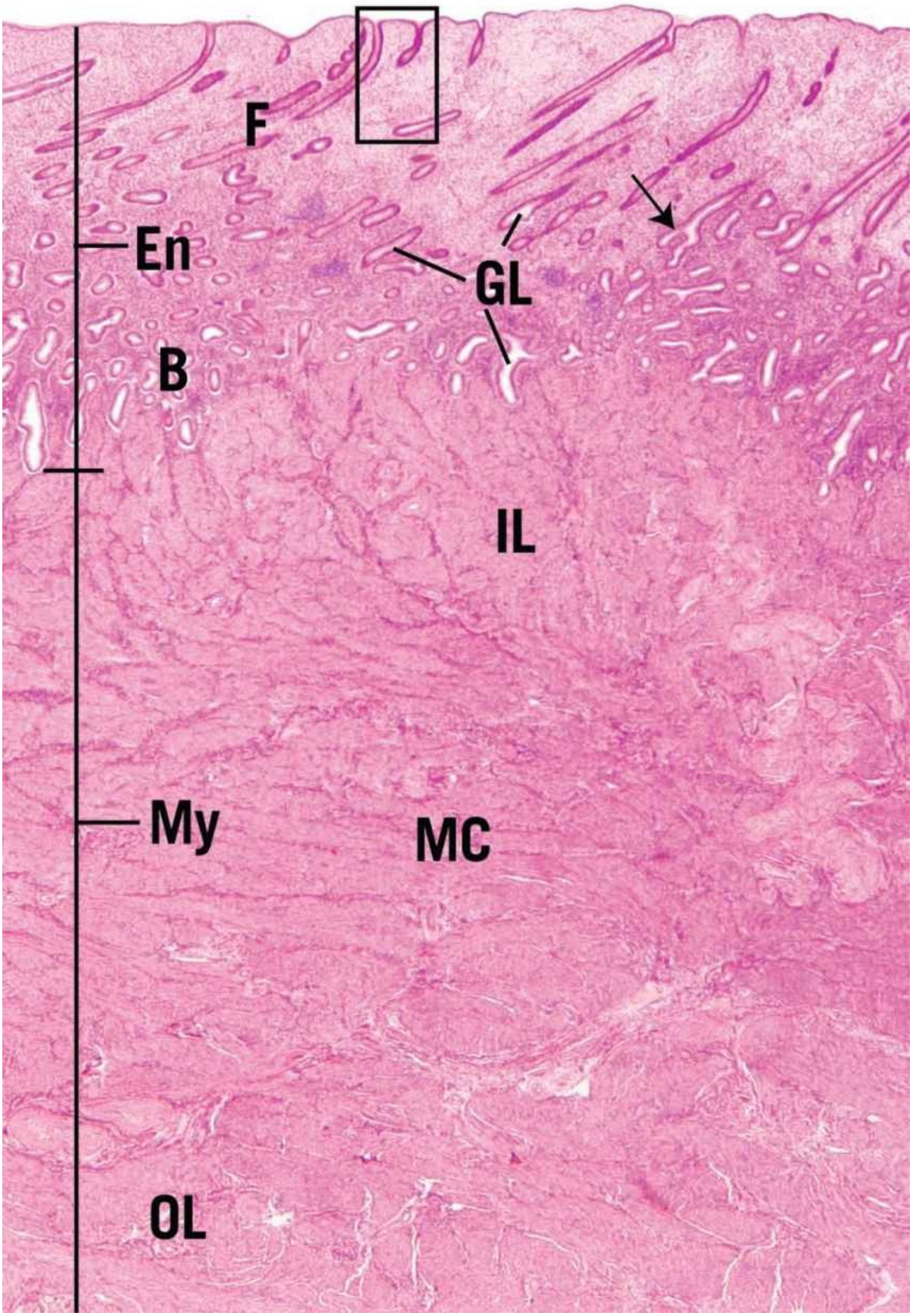
F
En
GL
B
IL
My
MC
OL

FIGURE 1

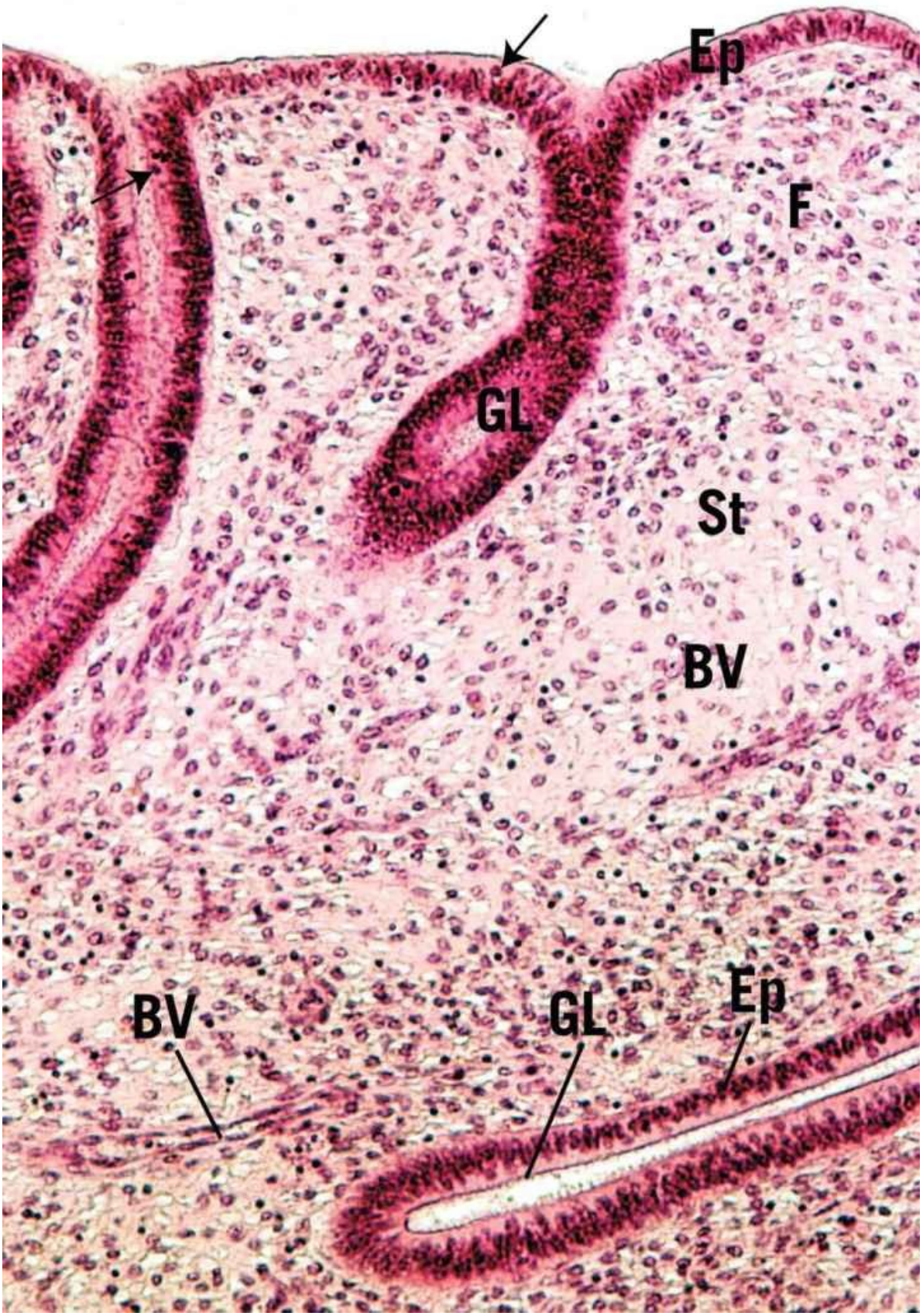
Ep
F
GL
St
BV
BV
GL
Ep

FIGURE 2

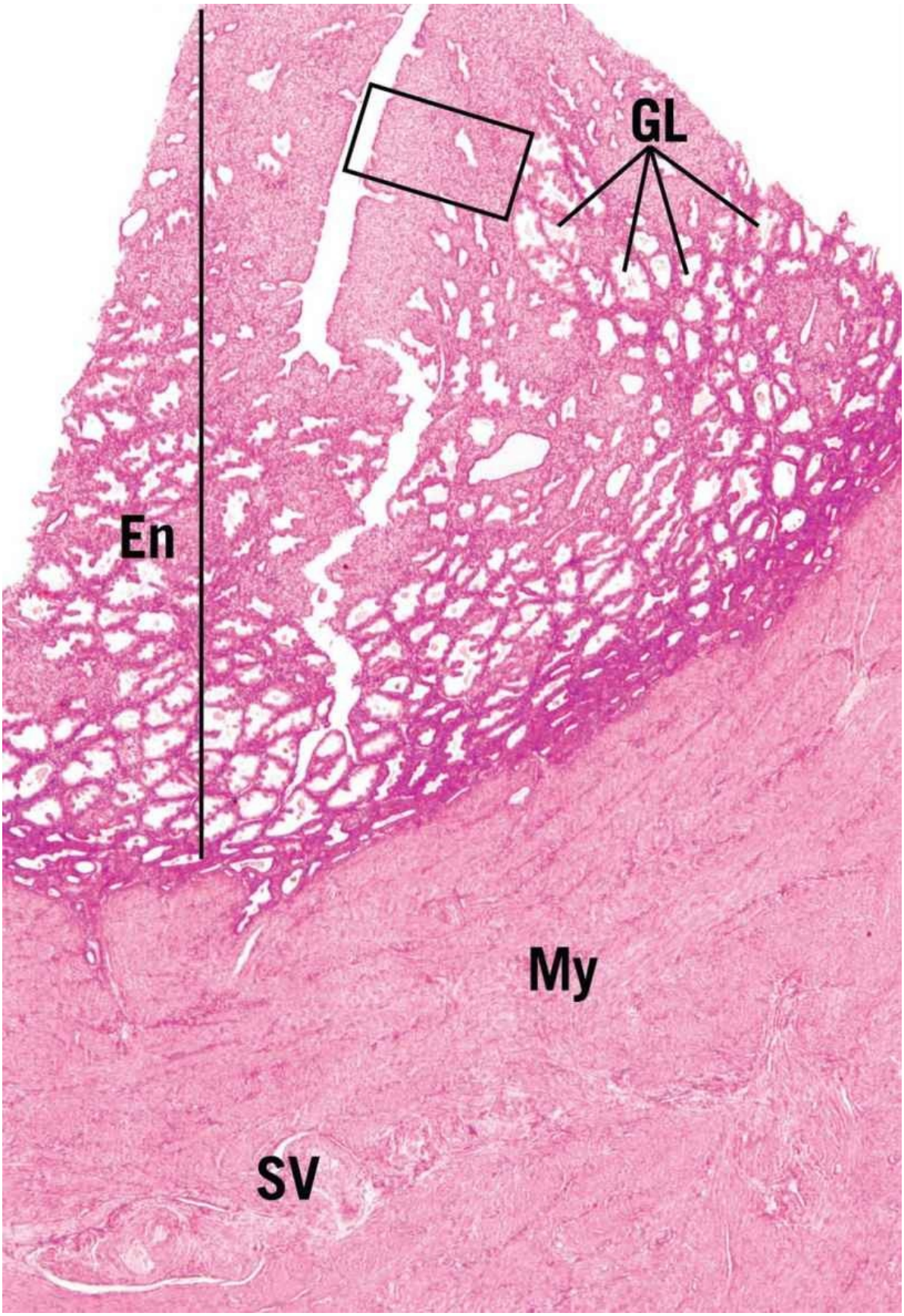
GL
En
My
SV

FIGURE 3

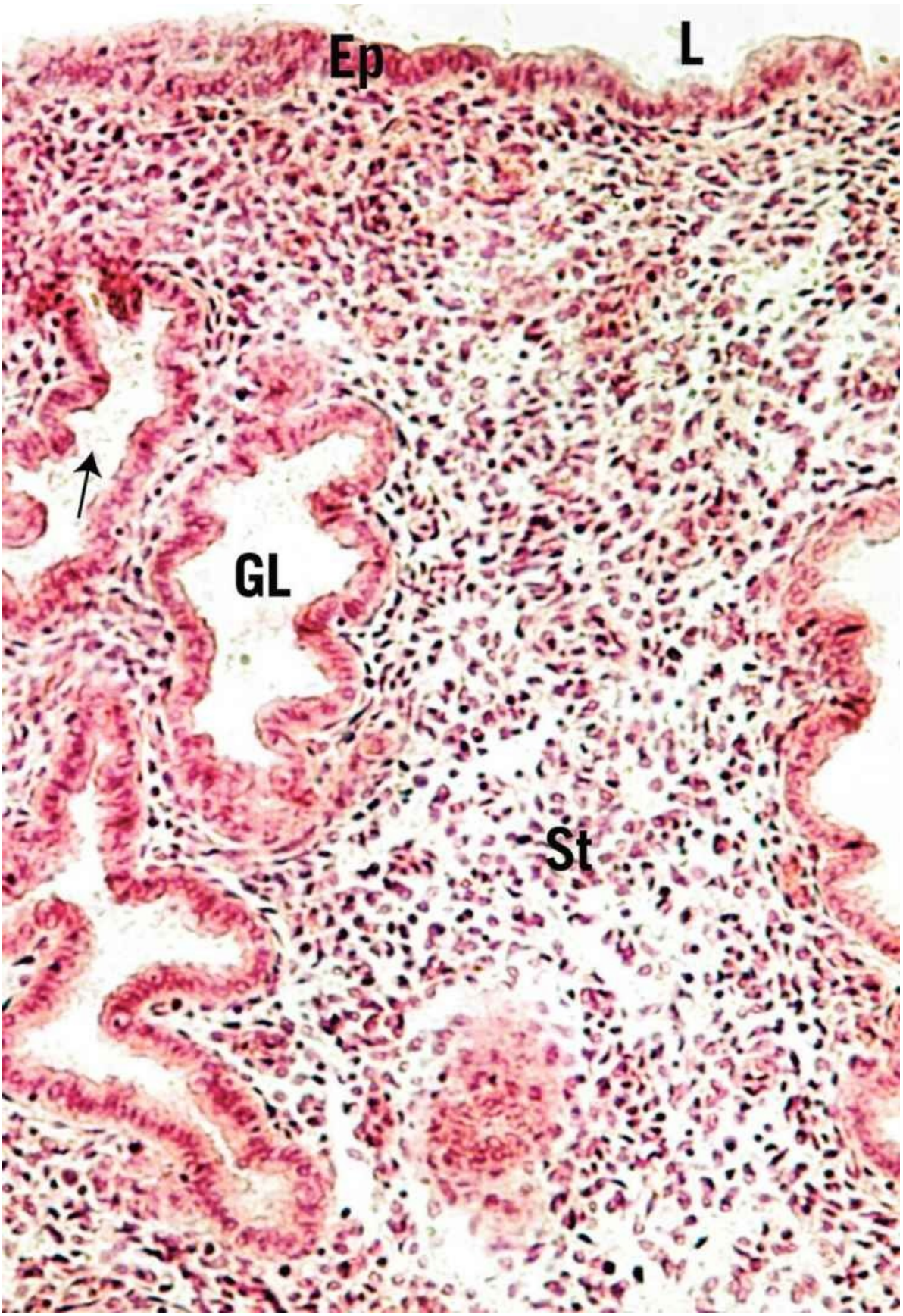
Ep
L
GL
St

FIGURE 4

PLATE 17-6 Uterus

FIGURE 1 Uterus. Midluteal phase. Human. Paraffin section. ×270.

During the midluteal phase, the endometrial **glands** (GL) become quite tortuous and corkscrew shaped, and the simple **columnar cells** (CC) accumulate glycogen (*arrow*). Observe that during this phase of the endometrium, the glycogen is basally located, displacing the **nucleus** (N) toward the center of the cell. Note also that the **stroma** (St) is undergoing a decidual reaction in that some of the connective tissue cells enlarge as they become engorged with lipid and glycogen. A **helical artery** (HA) is evident as several cross sections.

FIGURE 2 Uterus. Late luteal phase. Human. Paraffin section. ×132.

During the late luteal phase of the endometrium, the glands assume a characteristic ladder (or sawtooth) shape (*arrows*). The simple columnar **epithelial cells** (CC) appear pale and, interestingly, the position of the glycogen is now apical (*arrowheads*) rather than basal. The apical location of the glycogen imparts a ragged, torn appearance to the free surface of these cells. Note that the **lumina** (L) of the glands are filled with a glycogen-rich, viscous fluid. Observe also that the **stroma** (St) is infiltrated by numerous **leukocytes** (Le).

FIGURE 3 Uterus. Menstrual phase. Human. Paraffin section. ×132.

The menstrual phase of the endometrium is characterized by periodic constriction and sequential opening of **helical arteries** (HA), resulting in ischemia with subsequent necrosis of the superficial aspect of the functional layer. Due to these spasmodic contractions, sudden spurts of arterial blood

detach **necrotic fragments** (NF) of the superficial layers of the endometrium that are then discharged as menstrual flow. The endometrial stroma becomes engorged with blood, increasing the degree of ischemia, and eventually the entire functional layer is desquamated. Observe that the **lumen** (L) no longer possesses a complete epithelial lining (*arrowheads*). The *boxed area* is presented at a higher magnification in Figure 4.

FIGURE 4 Uterus. Menstrual phase. Human. Paraffin section. ×270.

This photomicrograph is a higher magnification of the *boxed area* of Figure 3. Observe that some of the endometrial **glands** (GL) are torn and a **necrotic fragment** (NF) has been detached from the **functional layer** (F) of the endometrium. The **stroma** (St) is infiltrated by leukocytes, whose dense **nuclei** (N) mask most of the endometrial cells. Note that some of the endometrial cells are still enlarged, indicative of the decidual reaction.

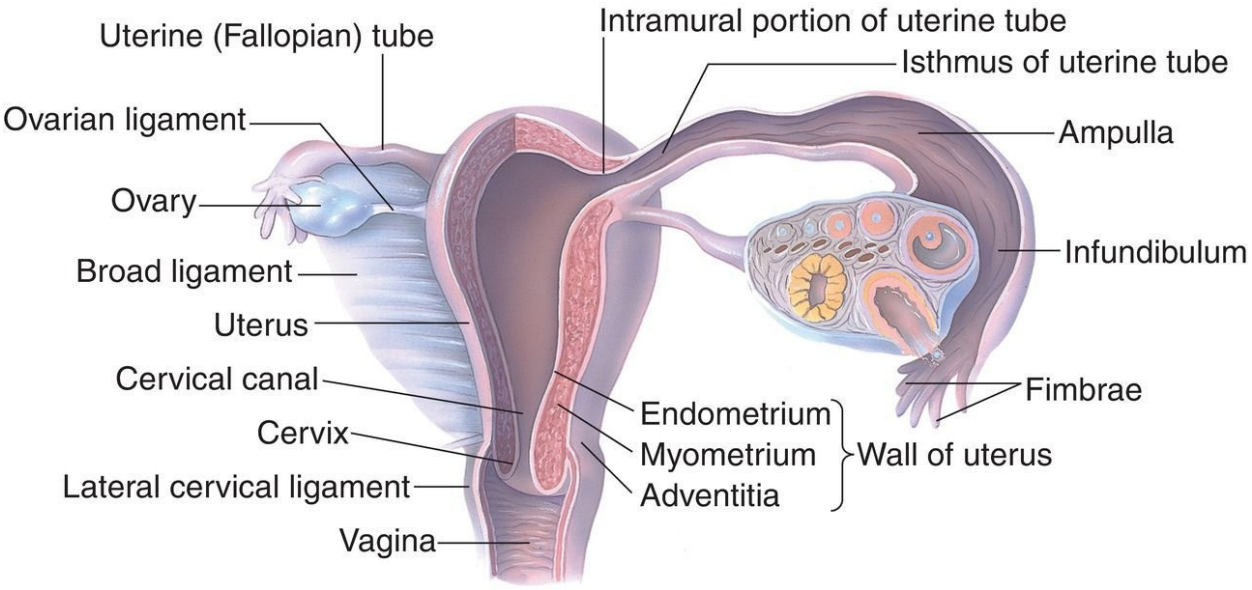

Female reproductive system

KEY

CC	columnar cell	**HA**	helical artery	**N**	nucleus
F	functional layer	**L**	lumen	**NF**	necrotic fragment
GL	gland	**Le**	leukocyte	**St**	stroma

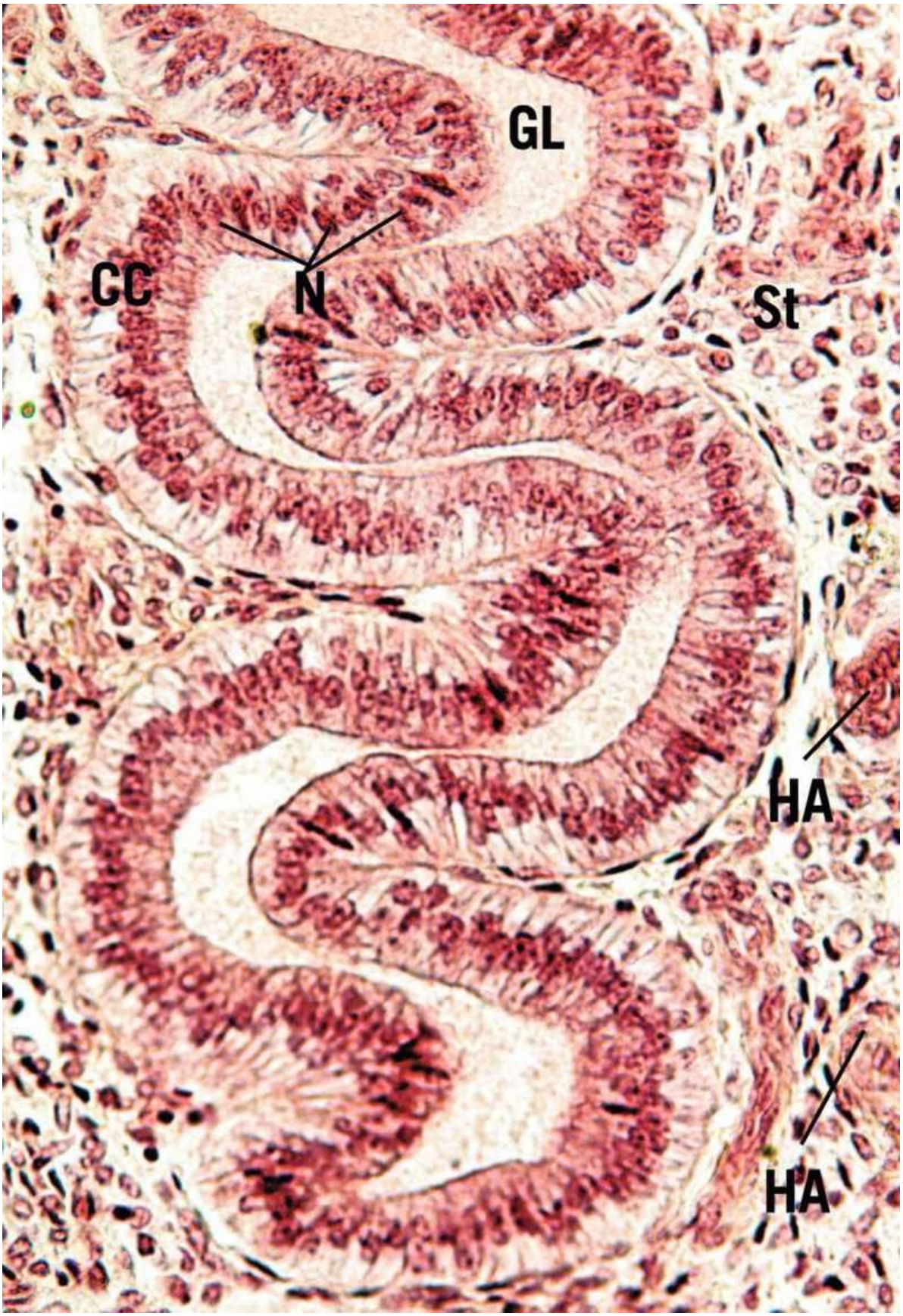
GL
CC
N
St
HA
HA

FIGURE 1

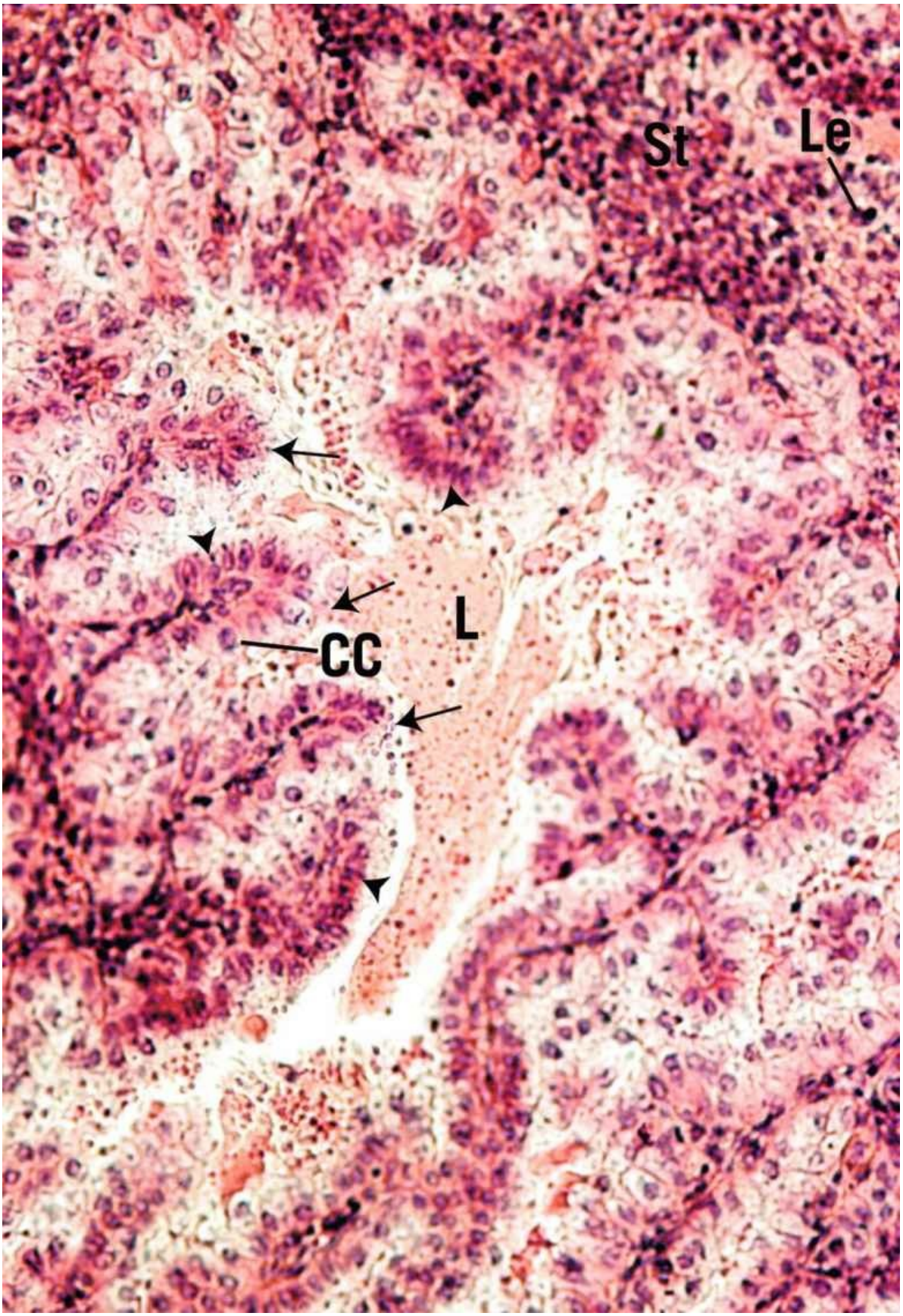
St
Le
L
CC

FIGURE 2

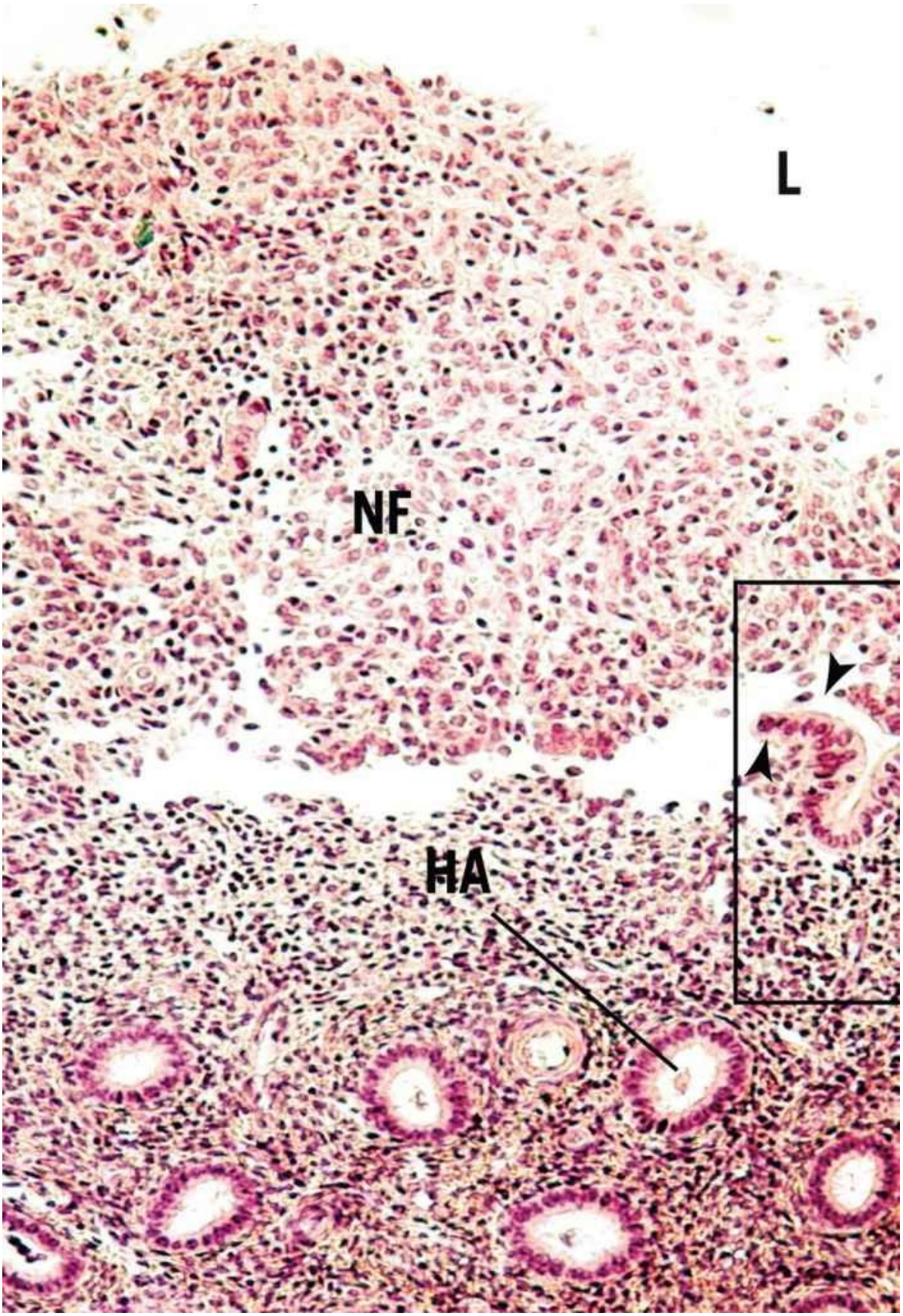
L
NF
HA

FIGURE 3

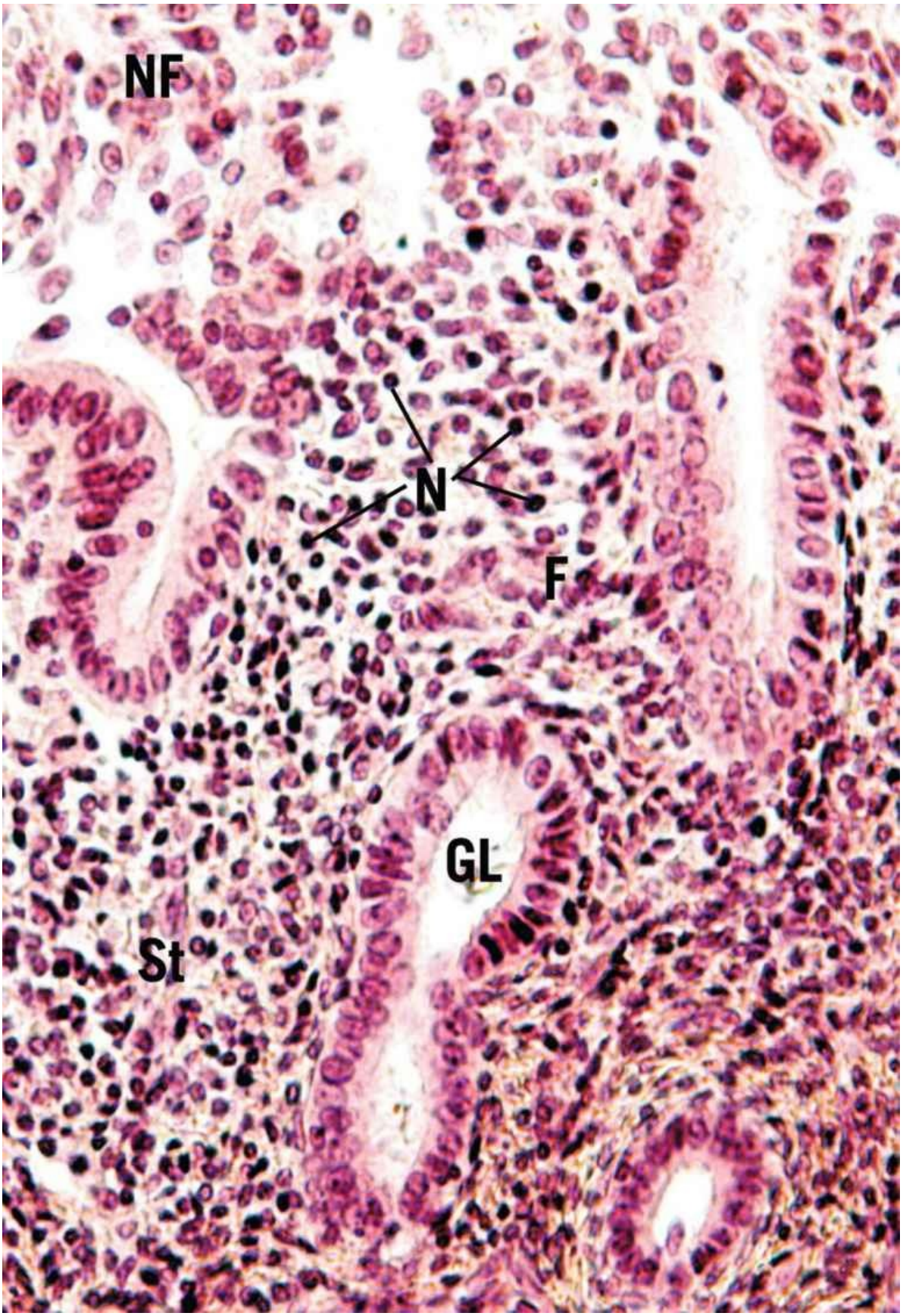
NF
N
F
GL
St

FIGURE 4

PLATE 17-7 Placenta and Vagina

FIGURE 1 Placenta. Human. Paraffin section. ×132.

The human placenta is intimately associated with the uterine endometrium. At this junction, the **decidua basalis** (DB) is rich in clumps of large, round to polygonal **decidual cells** (DC), whose distended cytoplasm is filled with lipid and glycogen. Anchoring **chorionic villi** (AV) are attached to the decidua basalis; other villi are blindly ending in the **intervillous space** (IS). These are the most numerous and are referred to as **terminal villi** (TV), most of which are cut in cross or oblique sections. These villi are freely branching and, in the mature placenta, are smaller in diameter than in the immature placenta. *Inset*. **Placenta. Human. Paraffin section.** ×270. Note that the **decidual cells** (DC) are round to polygonal in shape. Their **nuclei** (N) are more or less centrally located, and their cytoplasm appears vacuolated due to the extraction of glycogen and lipids during histologic preparation.

FIGURE 2 Placenta. Human. Paraffin section. ×270.

Cross sections of **terminal villi** (TV) are very simple in the mature placenta. They are surrounded by the **intervillous space** (IS) that, in the functional placenta, is filled with maternal blood. Hence, the cells of the villus act as a placental barrier. This barrier is greatly reduced in the mature placenta, as presented in this photomicrograph. The external layer of the terminal villus is composed of **syncytial trophoblasts** (ST), whose numerous **nuclei** (N) are frequently clustered together as **syncytial knots** (SK). The core of the villus houses numerous fetal **capillaries** (Ca) that are located usually in regions of the villus void of syncytial nuclei (*arrowheads*). Larger fetal **blood vessels** (BV) are also found in the core, surrounded by **mesoderm** (Me). The cytotrophoblasts and phagocytic Hofbauer cells of the immature placenta mostly disappear by the end of the pregnancy.

FIGURE 3 Vagina. l.s. Monkey. Plastic section. ×14.

The vagina is a fibromuscular tube, whose **vaginal space** (VS) is mostly obliterated since its walls are normally in contact with each other. This wall is composed of four layers: **mucosa** (Mu), **submucosa** (SM), **muscularis** (M), and **adventitia** (A). The mucosa consists of an **epithelium** (Ep) and underlying **lamina propria** (LP). Deep to the mucosa is the submucosa, whose numerous large blood vessels impart to it an erectile tissue appearance. The smooth muscle of the muscularis is arranged in two layers, an **inner circular** (IC) and a thicker **outer longitudinal** (OL). A region similar to the *boxed area* is presented at a higher magnification in Figure 4.

FIGURE 4 Vagina. l.s. Human. Paraffin section. ×132.

This photomicrograph is a higher magnification of a region similar to the *boxed area* in Figure 3. The stratified squamous nonkeratinized **epithelium** (Ep) of the vagina is characterized by the empty appearance of the cells, constituting most of its thickness. This is due to the extraction lipids and glycogen during histologic preparation. Observe that the cells in the deeper aspect of the epithelium possess fewer inclusions; therefore, their cytoplasm appears normal. Note also that the **lamina propria** (LP) is richly **vascularized** (BV) and always possesses numerous **leukocytes** (Le) (*arrows*). Finally, note the absence of glands and muscularis mucosae.

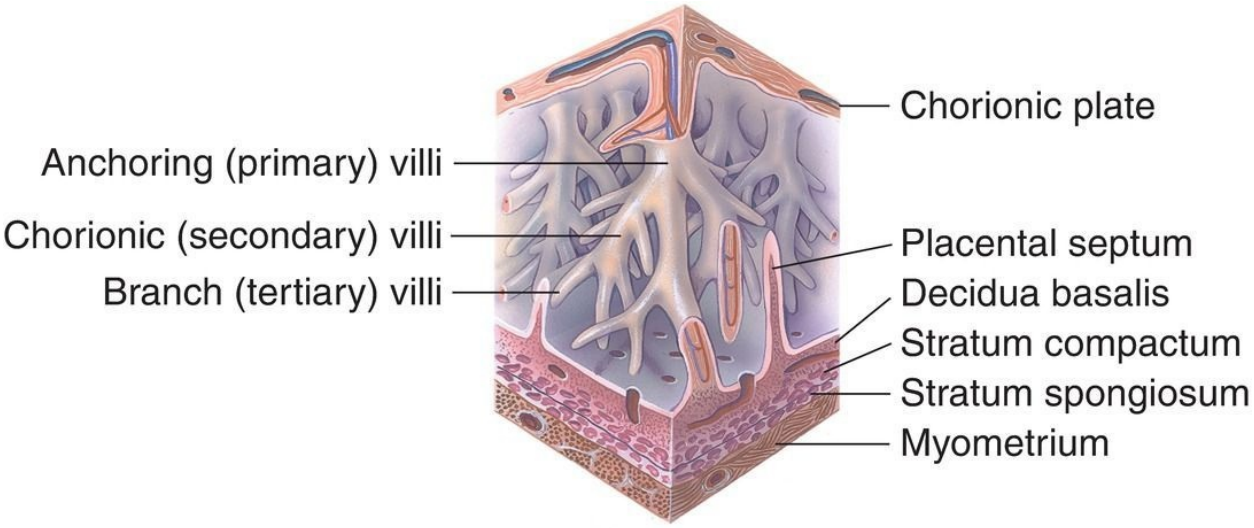

Placenta

KEY

A	adventitia	**IC**	inner circular muscle	**OL**	outer longitudinal muscle
AV	anchoring chorionic villus	**IS**	intervillous space	**SK**	syncytial knot
BV	blood vessel	**Mu**	mucosa	**SM**	submucosa
Ca	capillary	**Le**	leukocyte	**ST**	syncytial trophoblast
DB	decidua basalis	**LP**	lamina propria	**TV**	terminal villus
DC	decidual cell	**M**	muscularis	**VS**	vaginal space
Ep	epithelium	**Me**	mesoderm		
		N	nucleus		

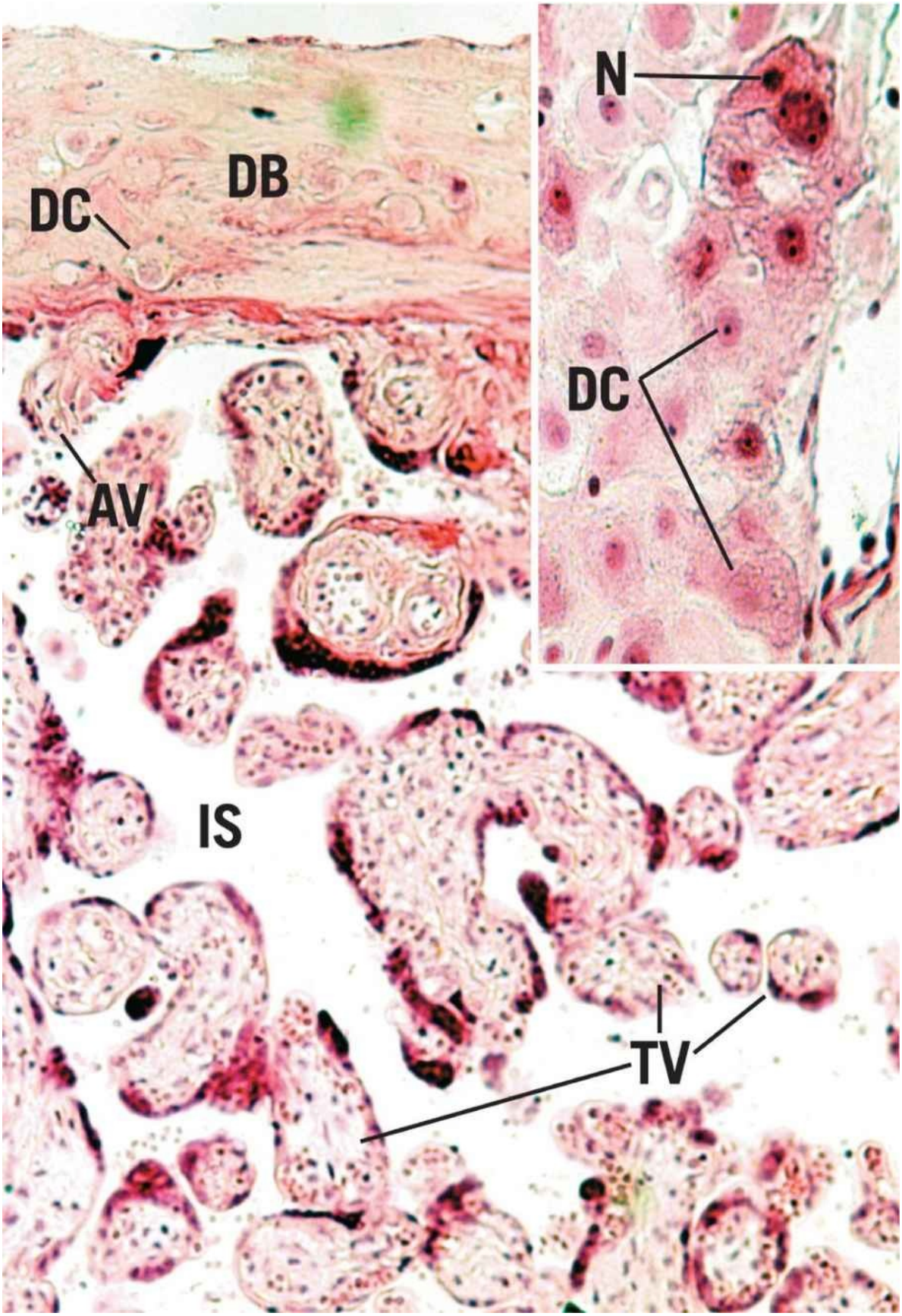
N
DB
DC
DC
AV
IS
TV

FIGURE 1

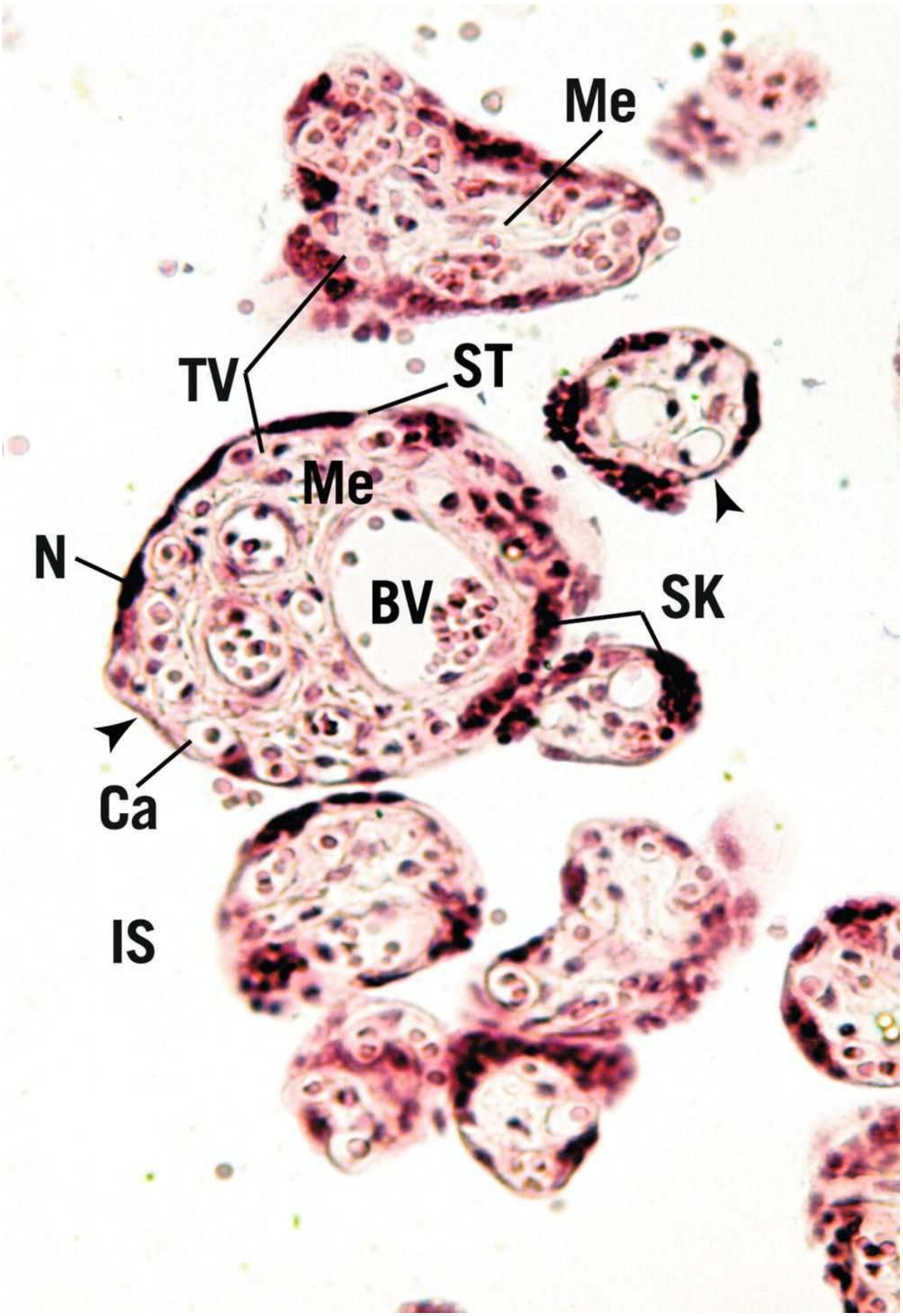
Me
TV
ST
Me
N
BV
SK
Ca
IS

FIGURE 2

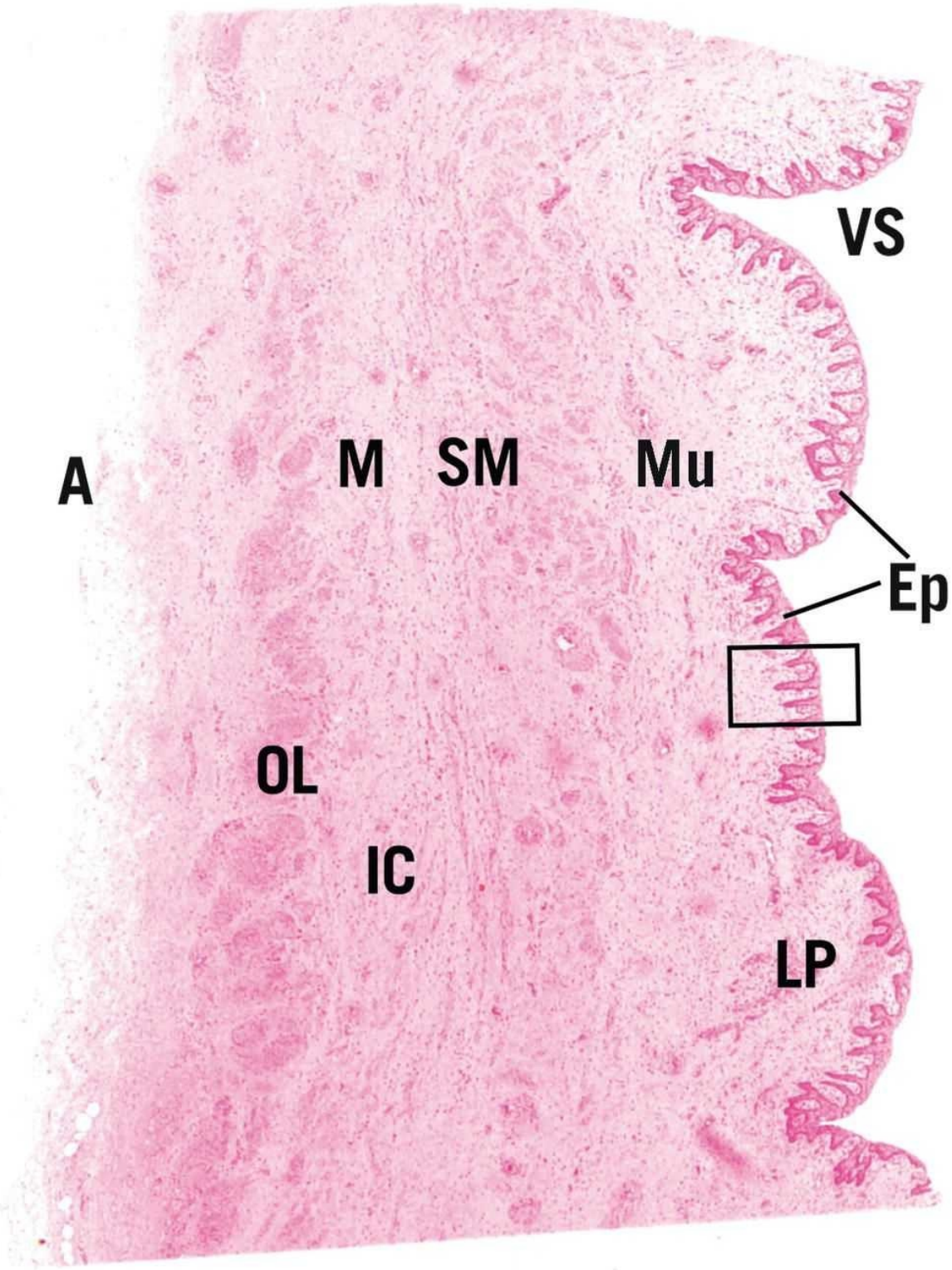
VS
A
M
SM
Mu
Ep
OL
IC
LP

FIGURE 3

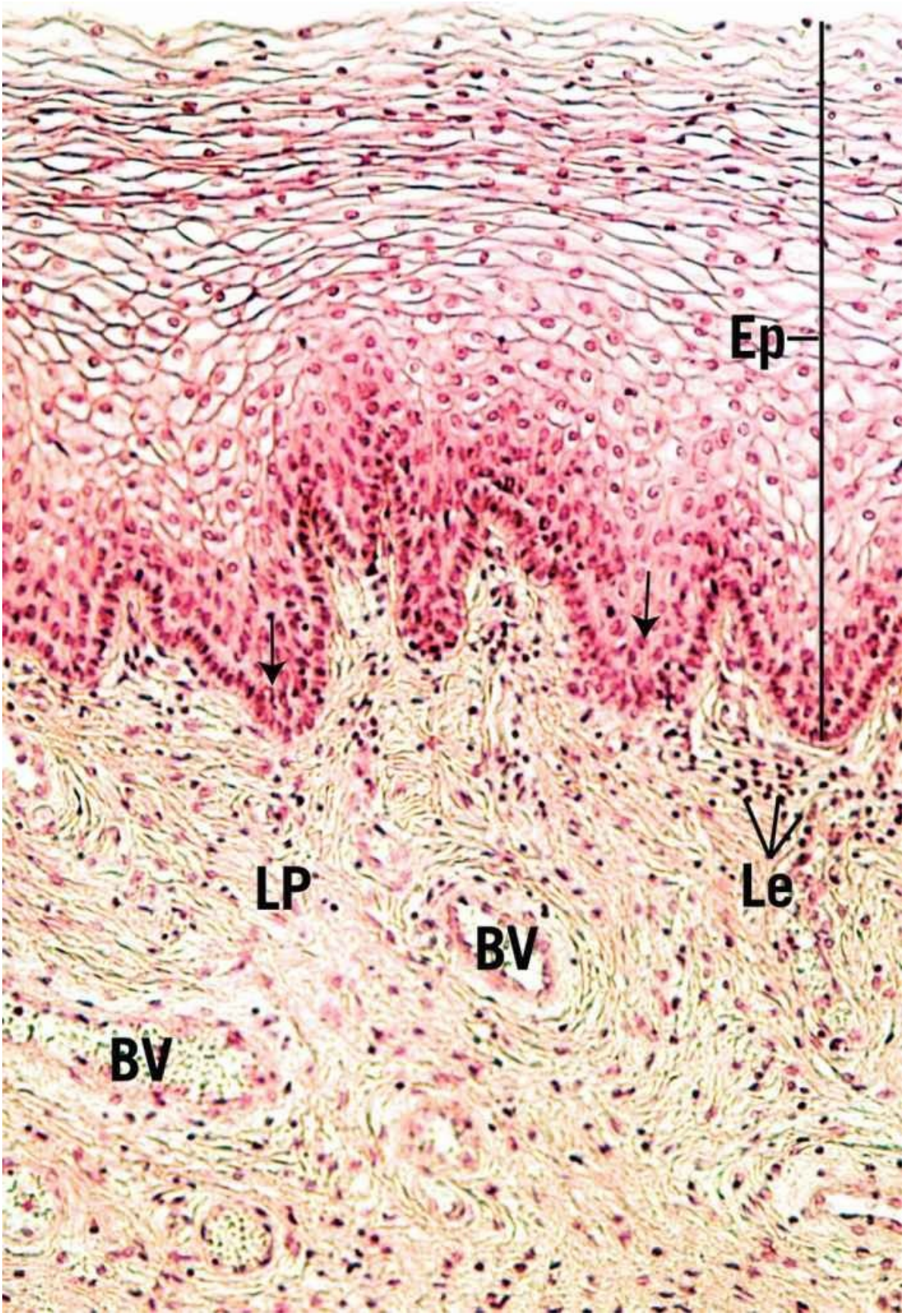
Ep
LP
BV
BV
Le

FIGURE 4

PLATE 17-8 Mammary Gland

FIGURE 1 Mammary gland. Inactive. Human. Paraffin section. ×132.

The mammary gland is a modified sweat gland that, in the resting stage, presents **ducts** (D) with occasional **buds of alveoli** (BA) branching from the blind ends of the duct. The remainder of the breast is composed of **dense collagenous connective tissue** (dCT) interspersed with lobules of fat. However, in the immediate vicinity of the ducts and buds of alveoli, the **connective tissue** (CT) is more loosely arranged. It is believed that this looser connective tissue is derived from the papillary layer of the dermis. Compare this photomicrograph with Figure 2.

FIGURE 2 Mammary gland. Lactating. Human. Paraffin section. ×132.

During pregnancy, the **ducts** (D) of the mammary gland undergo major development, in that the buds of alveoli proliferate to form lobules (Lo) composed of numerous alveoli (Al). The interlobular **connective tissue** (CT) becomes reduced to thin sheets in regions; elsewhere, it maintains its previous character to support the increased weight of the breast. Observe that the connective tissue in the immediate vicinity of the ducts and lobules (*arrows*) retains its loose consistency. Compare this photomicrograph with Figure 1.

FIGURE 3 Mammary gland. Lactating. Human. Paraffin section. ×132.

The lactating mammary gland presents numerous **lobules** (Lo) of **alveoli** (Al) that are tightly packed so that the **connective tissue** (CT) elements are greatly compressed. This photomicrograph clearly illustrates the crowded nature of this

tissue. Although this tissue bears a superficial resemblance to the histology of the thyroid gland, the presence of ducts and branching alveoli (*arrows*), as well as the lack of colloid material, should assist in distinguishing this tissue as the active mammary gland. *Inset*. **Mammary gland. Lactating Human. Paraffin section.** ×270. Observe the branching (*arrows*) of this alveolus, some of whose simple cuboidal **epithelial cells** (Ep) appear vacuolated (*arrowheads*). Note also that the **lumen** (L) contains fatty secretory product (**milk**).

FIGURE 4 Mammary gland. Nipple. Human. Paraffin section. ×14.

The large, conical nipple of the breast is covered by a thin **epidermis** (Ed), composed of stratified squamous keratinized epithelium. Although the nipple possesses neither hair nor sweat glands, it is richly endowed with **sebaceous glands** (SG). The dense irregular collagenous **connective tissue** (CT) core displays numerous longitudinally positioned lactiferous ducts that pierce the tip of the nipple to convey milk to the outside. The lactiferous ducts are surrounded by an extensive network of **smooth muscle** fibers (SM) that are responsible for the erection of the nipple, elevating it to facilitate the suckling process. The region immediately surrounding the nipple is known as the **areola** (Ar).

KEY

Al	alveolus	**D**	duct	**L**	lumen
Ar	areola	**dCT**	dense connective tissue	**Lo**	lobule
BA	buds of alveoli	**Ed**	epidermis	**SM**	smooth muscle
CT	connective tissue	**Ep**	epithelium	**SG**	sebaceous gland

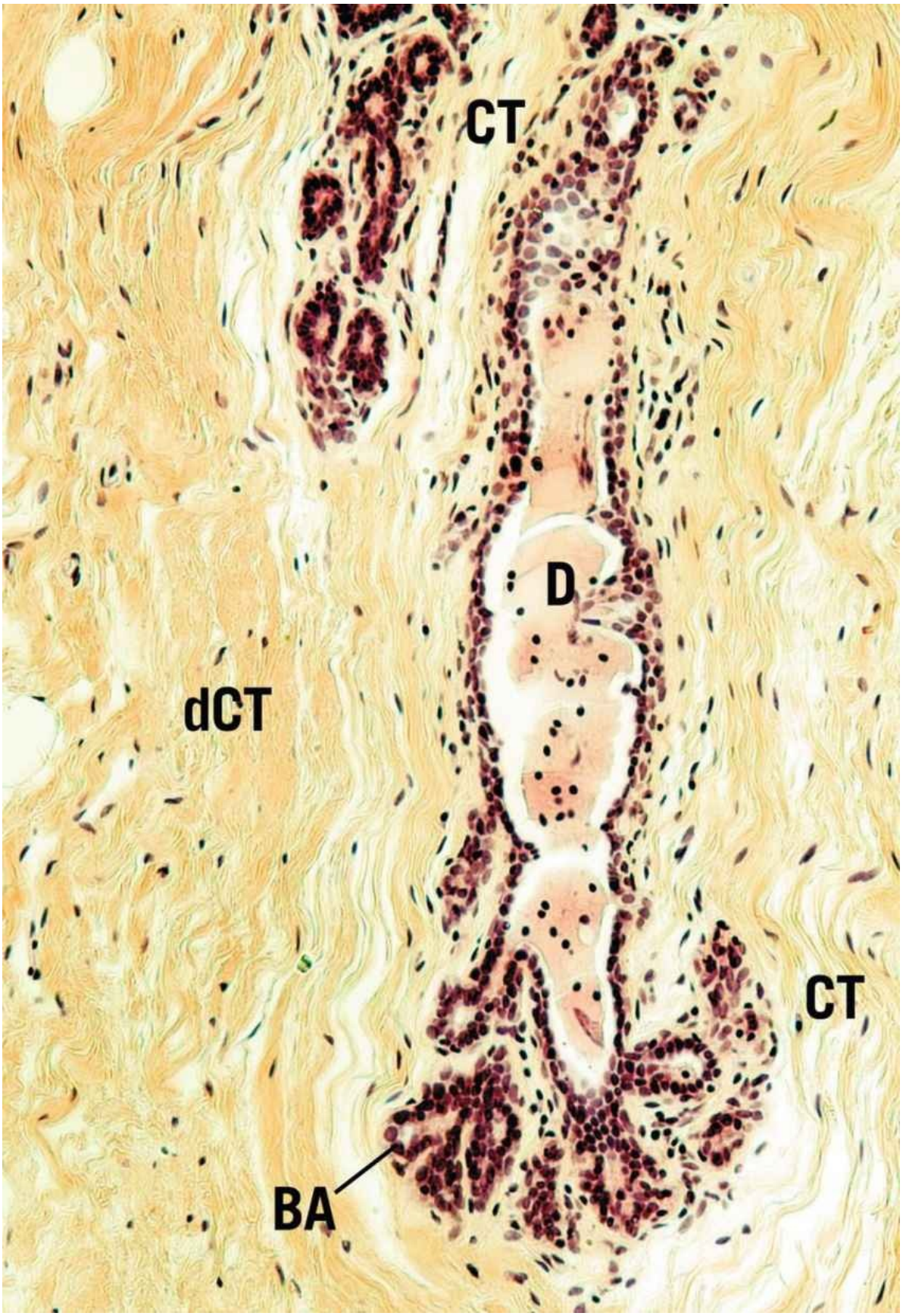
CT
D
dCT
CT
BA

FIGURE 1

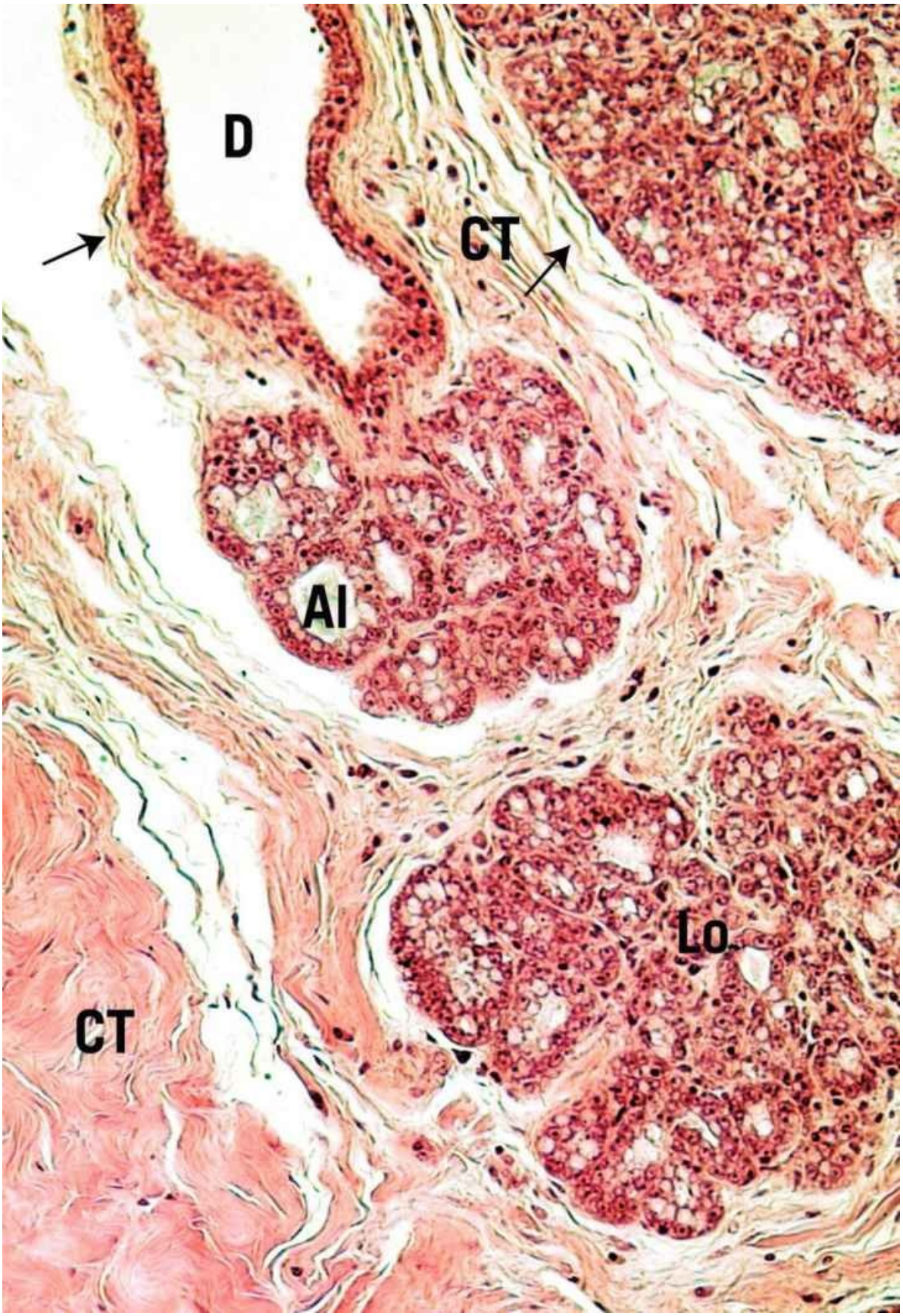
D
CT
Al
Lo
CT

FIGURE 2

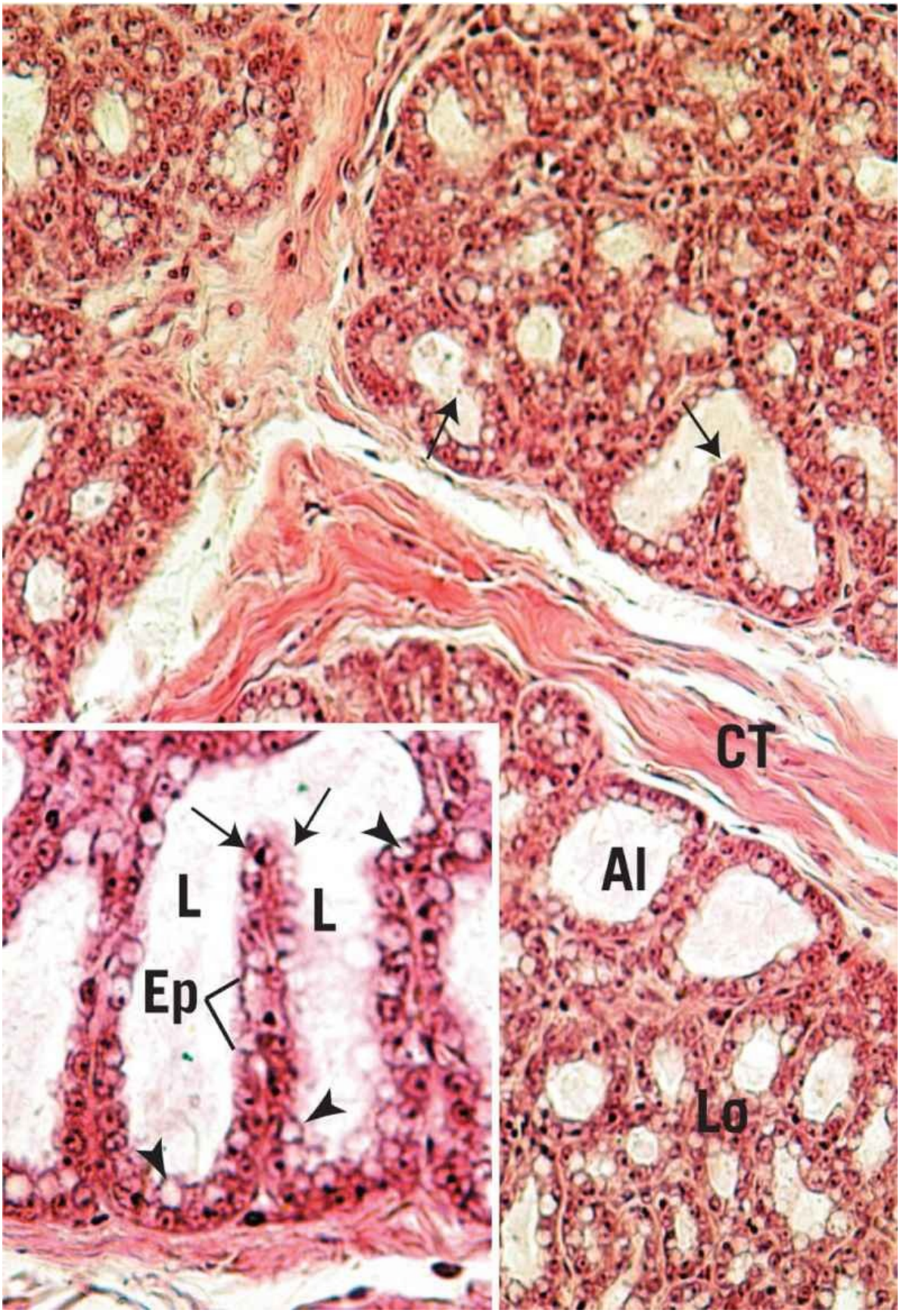
CT
Al
Lo
L
L
Ep

FIGURE 3

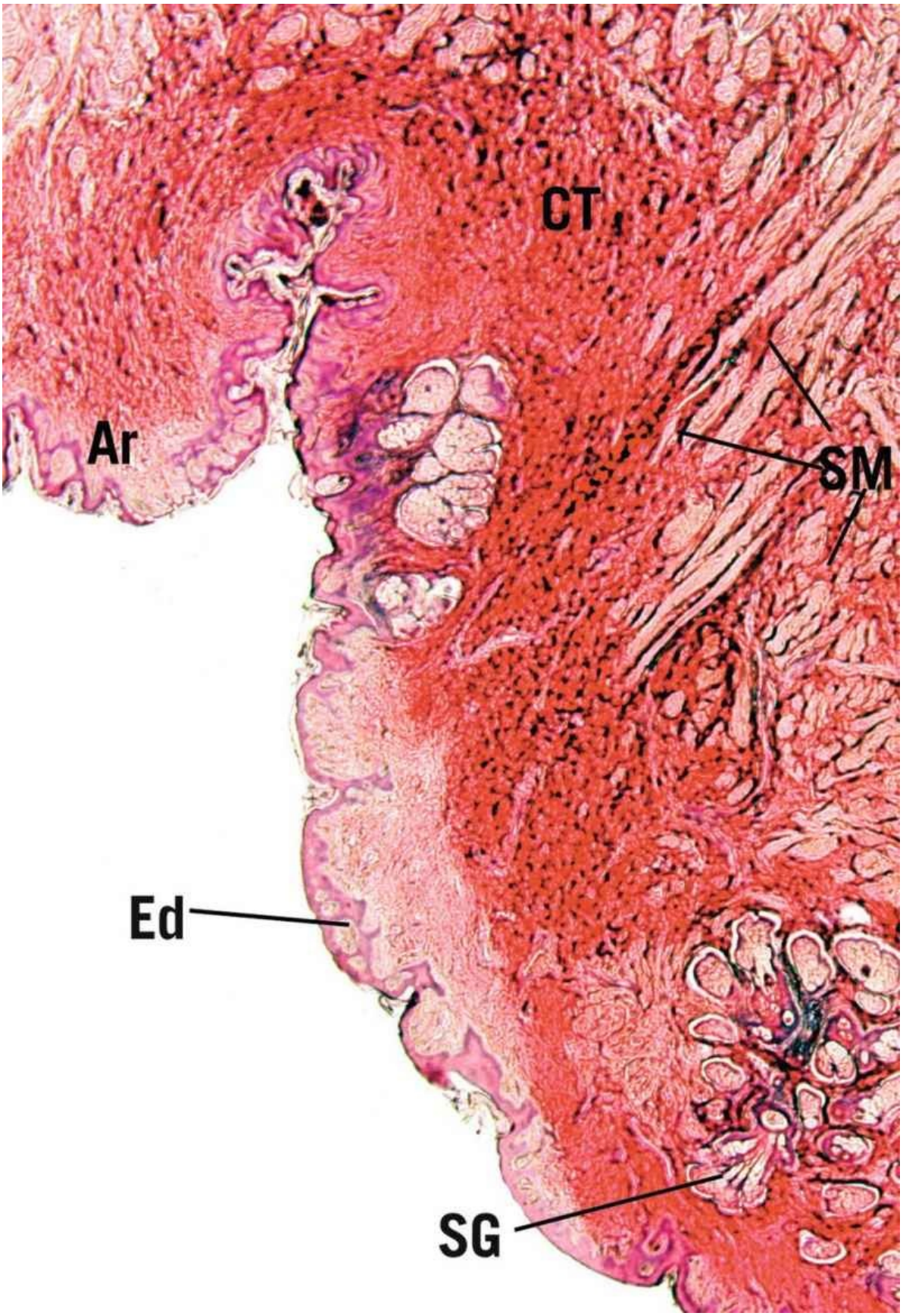
CT
Ar
SM
Ed
SG

FIGURE 4

Selected Review of Histologic Images

REVIEW PLATE 17-1

FIGURE 1 Ovary cortex. Rabbit. Paraffin section. ×540.

This high magnification photomicrograph of the ovarian cortex displays the **germinal epithelium** (GE) covering the **tunica albuginea** (TA) of the ovary. The highly cellular **stroma** (St) of the cortex houses the ovarian follicles. The small **primordial follicles** (PF), the **nuclei of the primary oocytes** (PFN), and the **nuclei of the flattened follicular cells** (FCN) are clearly evident.

FIGURE 2 Ovary cortex. Rabbit. Paraffin section. ×132.

The **stroma** (St) of the ovarian cortex envelops ovarian follicles in various stages of maturation. **Unilaminar primary follicles** (U1) are much smaller than the **multilaminar primary follicles** (M1). The **nuclei** (N) of the primary follicles are clearly evident. The comparatively large secondary follicle is distinguishable by the **follicular fluid** (FF) accumulation among the **follicular cells** (FC). The **basement membrane** (BM) separates the follicular cells from the very cellular **theca interna** (TI), which is surrounded by the more fibrous **theca externa** (TE).

FIGURE 3 Oviduct. Human. Paraffin section. ×132.

The oviduct is a muscular tube that extends from the vicinity of the ovary and

ends in the lumen of the uterus. Its highly folded **mucosa** (Mu) is composed of a **simple columnar epithelium** (E) and a connective tissue **lamina propria** (LP) with a rich **vascular supply** (BV). The muscularis consists of two layers of smooth muscle, an **inner circular** (IC) and an outer longitudinal.

FIGURE 4 Oviduct. Human. Paraffin section. ×540.

The mucosa of the oviduct has a connective tissue lamina propria and a simple columnar epithelium. The epithelium is composed of two cell types, a narrower peg cell and a wider ciliated cell whose **cilia** (*arrowhead*) project into the **lumen** (L) of the oviduct. The epithelium is separated from the lamina propria by a **basement membrane** (*arrow*). Frequently, **white blood cells** (BC) penetrate the basement membrane as they migrate from the lamina propria into the lumen of the oviduct.

KEY

BM	basement membrane	**L**	lumen	**TA**	tunica albuginea
BV	blood vessel (vascular supply)	**LP**	lamina propria	**TE**	theca externa
E	simple columnar epithelium	**M1**	multilaminar primary follicle	**TI**	theca interna
FC	follicular cell	**Mu**	mucosa	**U1**	unilaminar prinmary follicle
FCN	nucleus of follicular cell	**N**	nucleus	**WBC**	white blood cell
FF	follicular fluid	**PF**	primordial follicle		
GE	germinal epithelium	**PFN**	nucleus of the primary oocyte		
IC	inner circular layer	**St**	stroma		

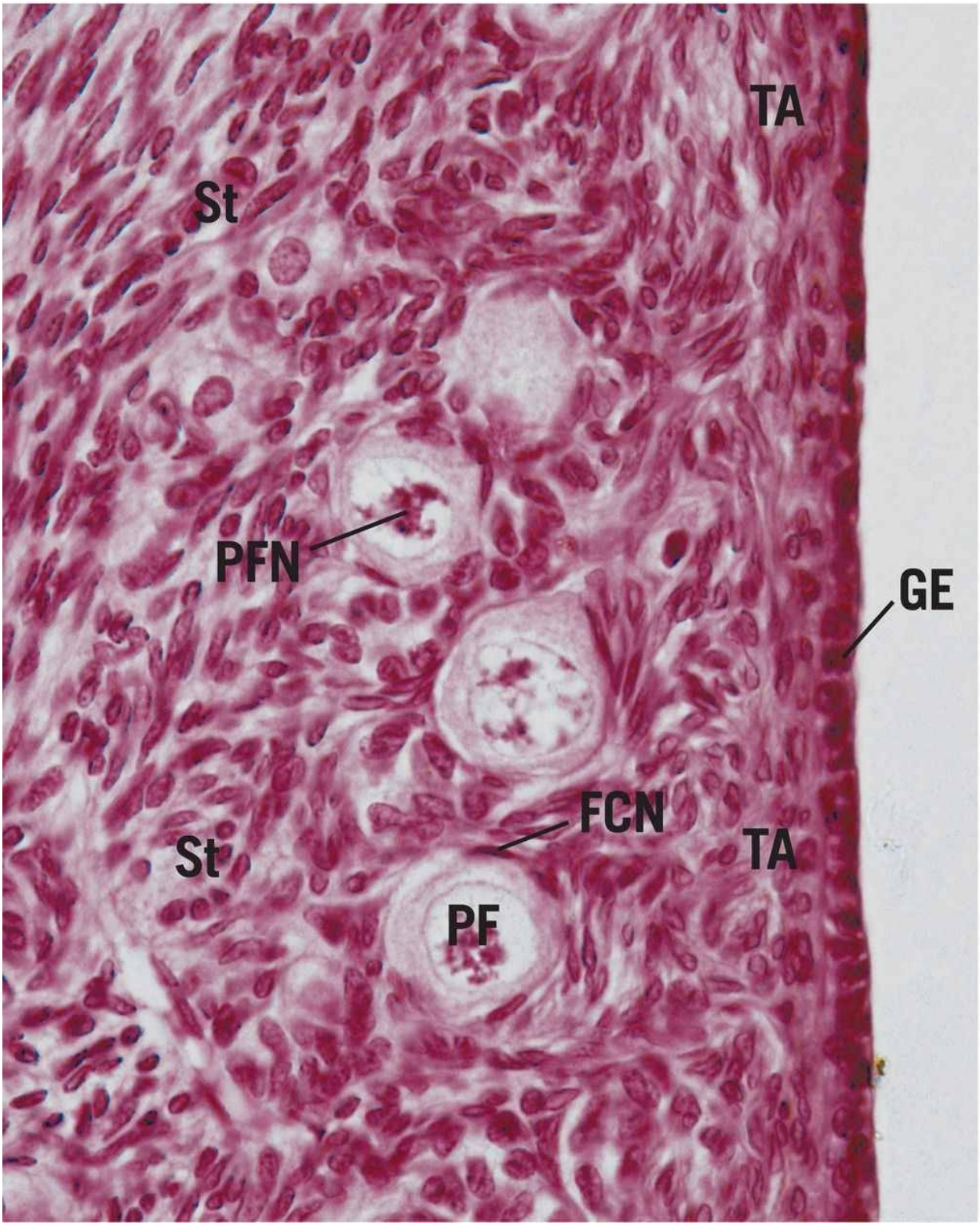

FIGURE 1

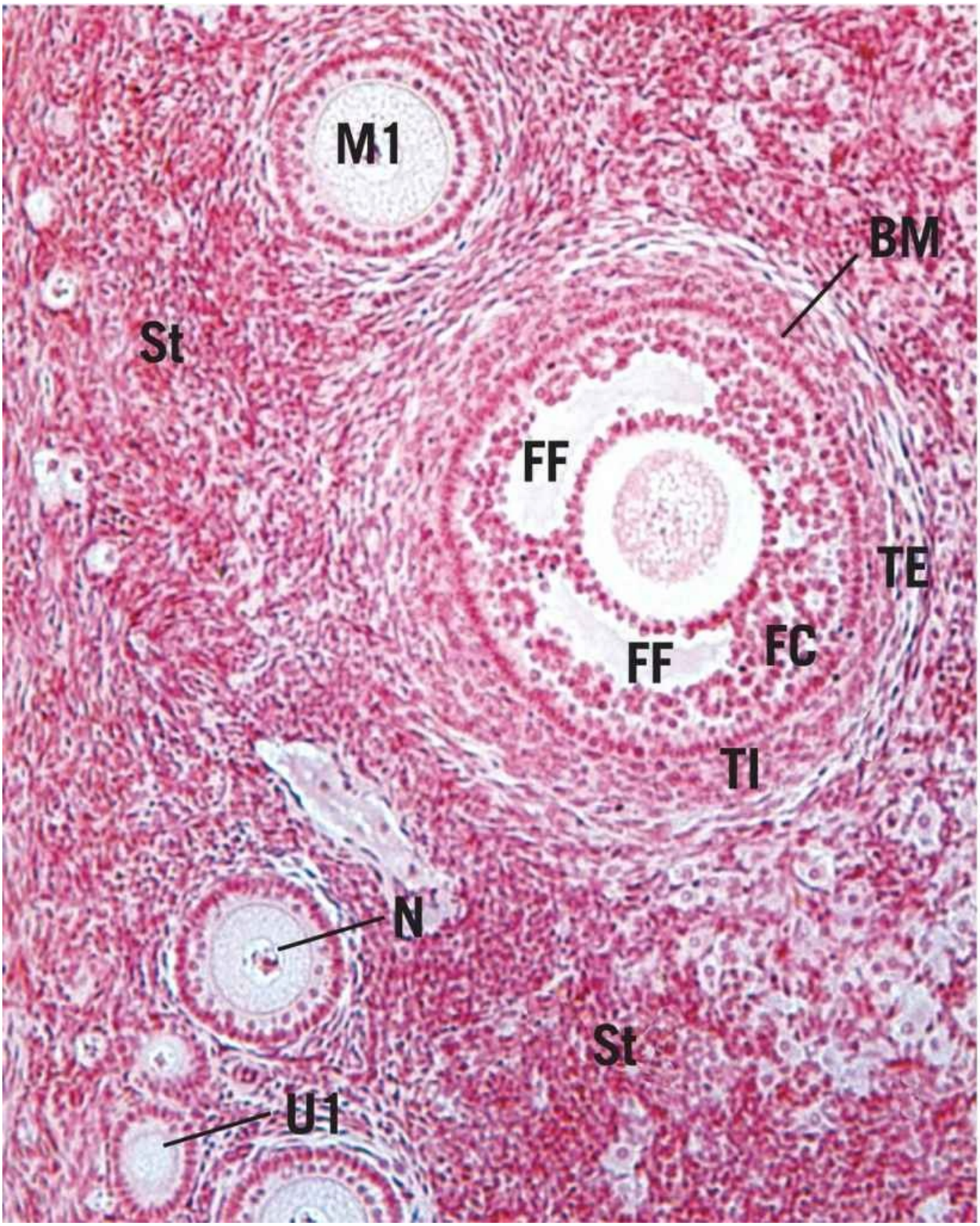

FIGURE 2

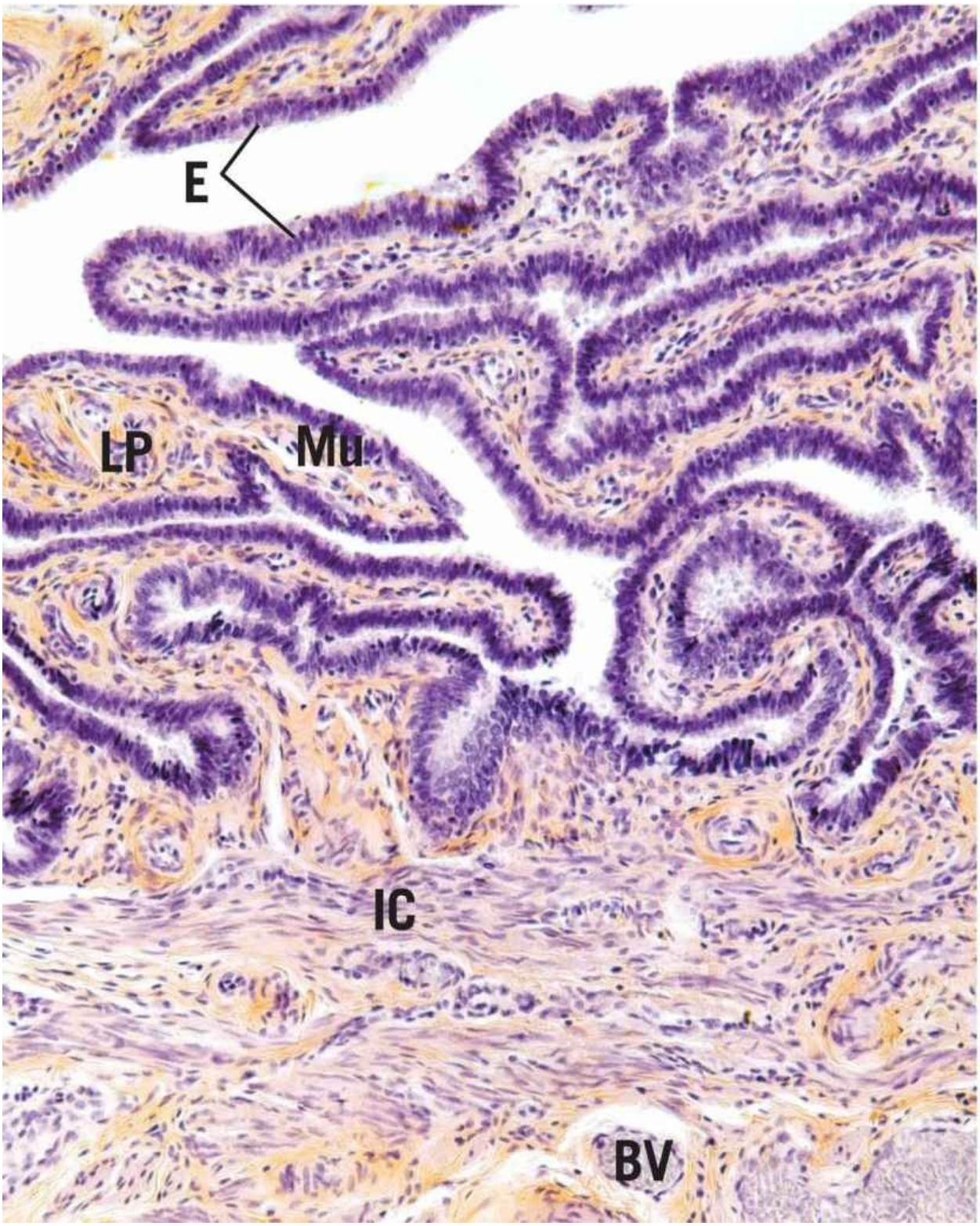

FIGURE 3

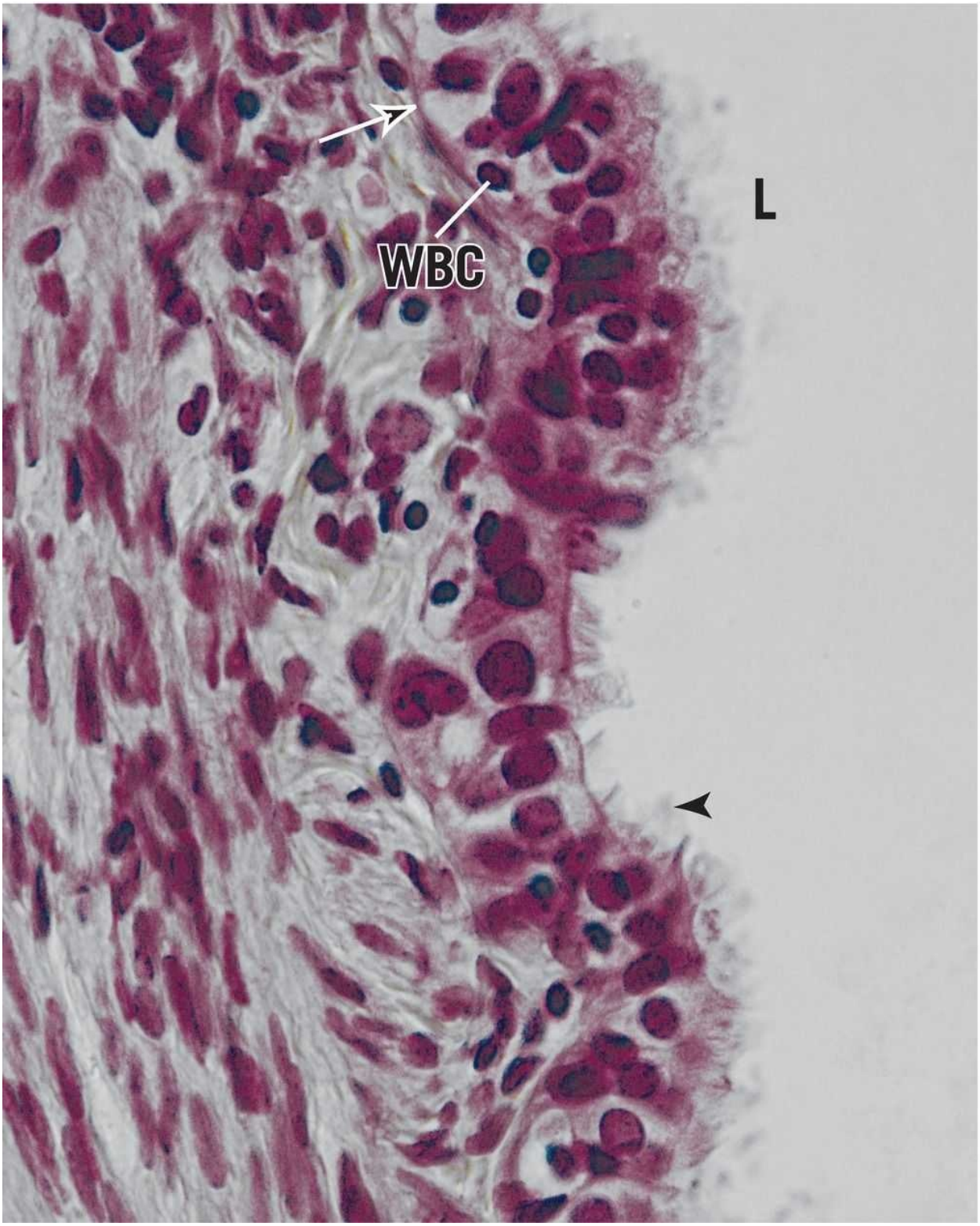

FIGURE 4

REVIEW PLATE 17-2

FIGURE 1 Uterus. Menstrual phase. Human. Paraffin section. ×132.

During the menstrual phase of the uterus, the superficial layer of the endometrium is dislodged and is released into the **lumen** (L) of the uterus as **necrotic fragments** (NF). During the early menstrual phase, some of the **epithelium** (E) and some of the **uterine glands** (GL) are still intact as are the **helical arteries** (HA).

FIGURE 2 Uterus. Late luteal (secretory) phase. Human. Paraffin section. ×132.

The **endometrium** (En) during the late luteal phase is characterized by intricate folding of the **uterine glands** (GL) and the presence of **secretory product** (SP) in their lumen. The **myometrium** (My) of the uterus is composed of three indistinct layers of smooth muscle cells.

FIGURE 3 Mammary gland. Lactating. Human. Paraffin section. ×132.

The lactating mammary gland is composed of many lobules separated from each other by connective tissue **septa** (Se). The lobes are composed of **alveoli** (Al) whose lumina contain **milk** (M) that is delivered into lactiferous ducts to be discharged into lactiferous sinuses at the base of the nipple.

FIGURE 4 Vagina. Human. Paraffin section. ×132.

The human vagina is lined by a very thick **stratified squamous nonkeratinized epithelium** (E) whose surface cells are rich in lipids and glycogen. These are extracted during histologic preparation leaving **empty spaces** (*arrows*) in the

epithelial cells. The epithelium is separated from the **lamina propria** (LP) by a **basement membrane** (BM). Many of the small, round nuclei in the region of the lamina propria nearest the overlying epithelium belong to migrating white blood cells.

KEY

Al	alveolus	**HA**	helical artery	**NF**	necrotic fragment
BM	basement membrane	**L**	lumen	**Se**	septa
E	epithelium	**LP**	lamina propria	**SP**	secretory product
En	endometrium	**M**	milk		
GL	uterine gland	**My**	myometrium		

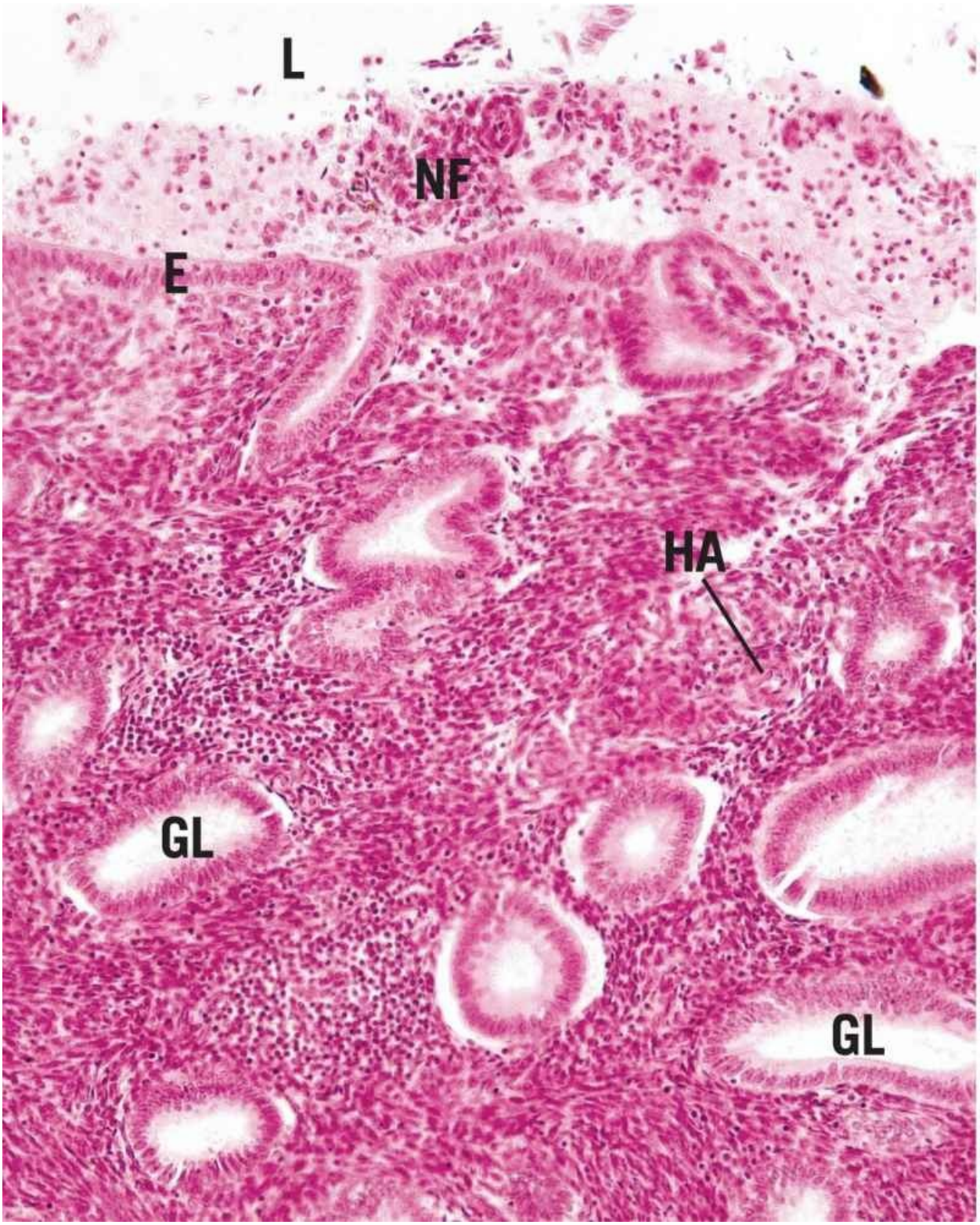

FIGURE 1

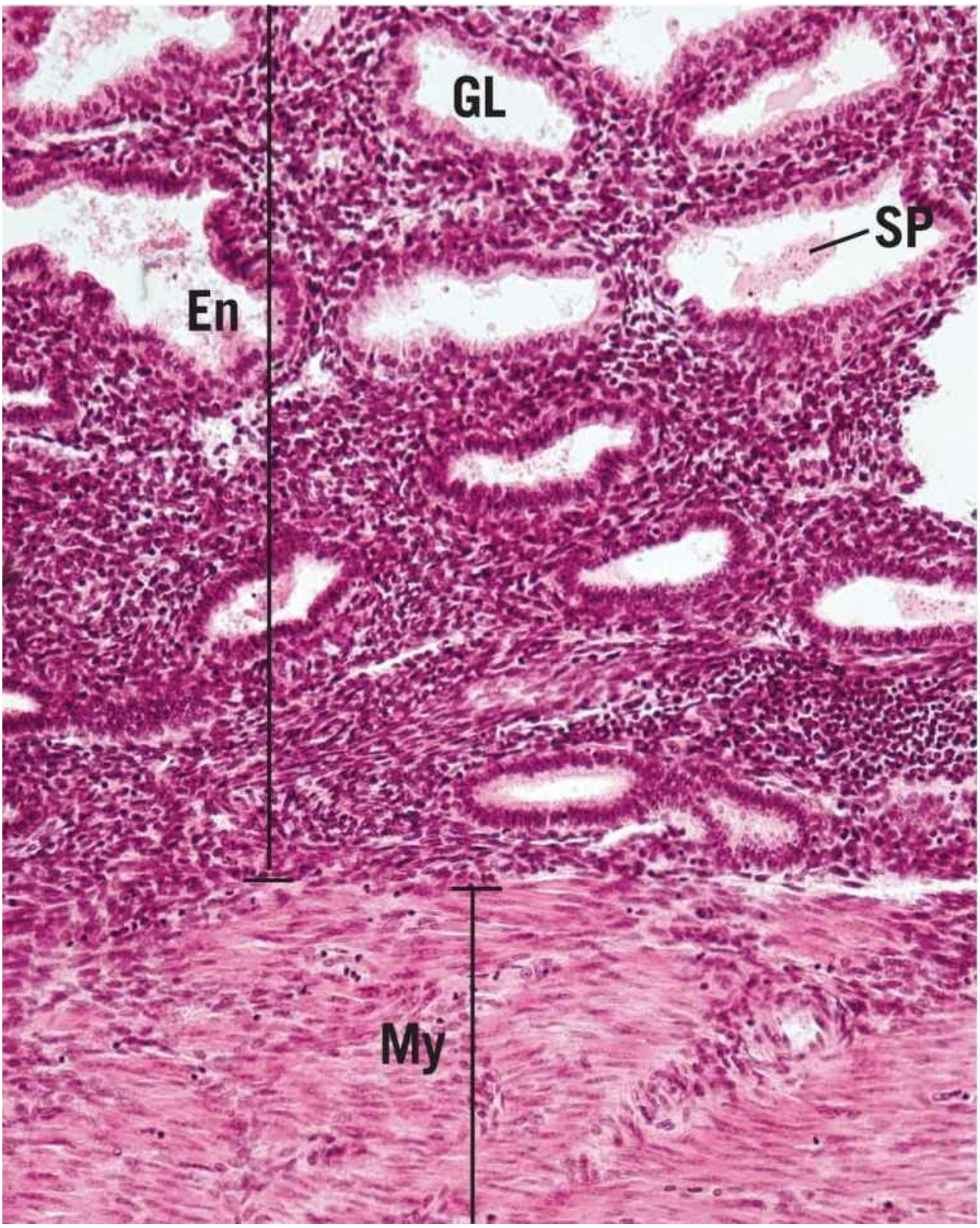

FIGURE 2

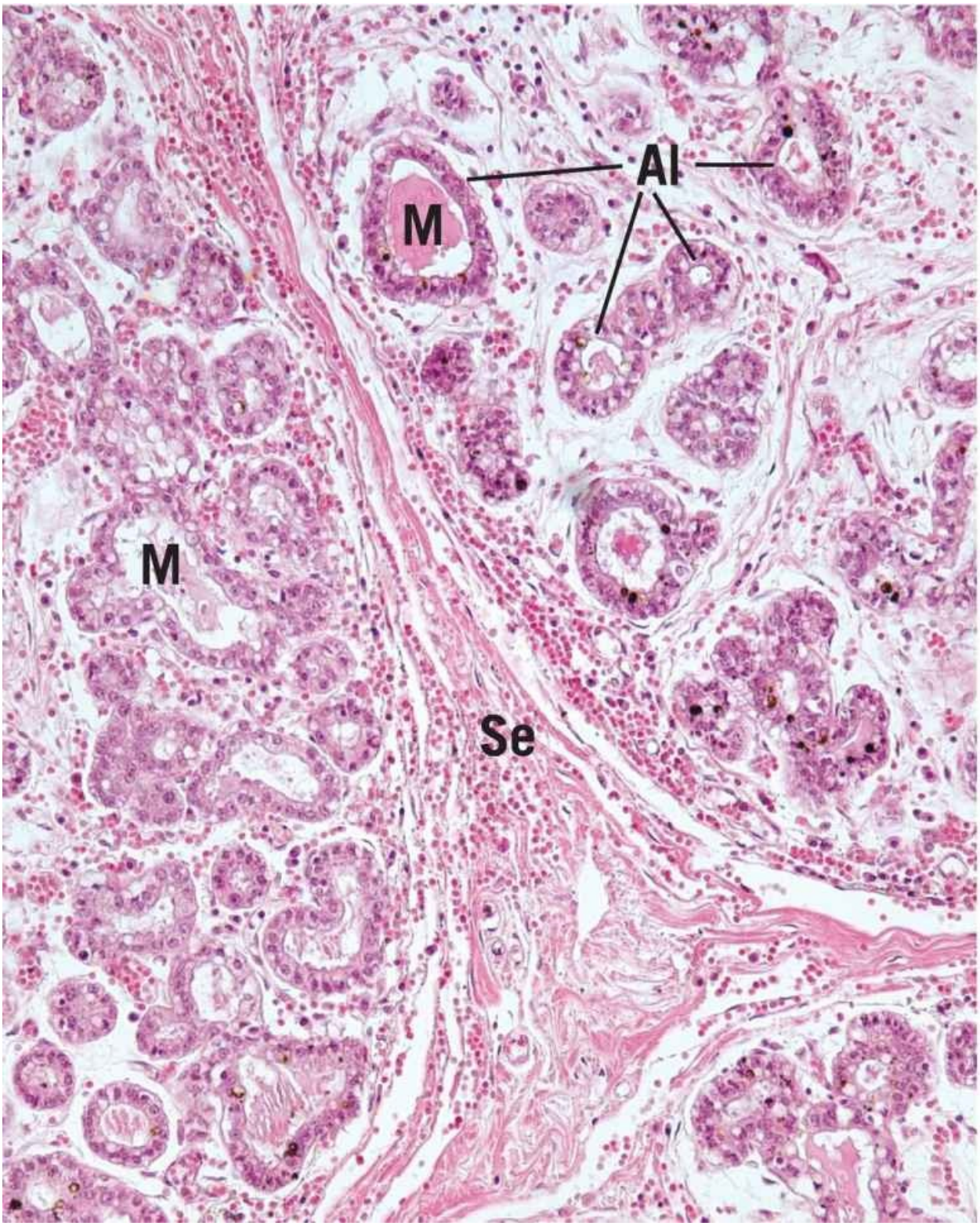

FIGURE 3

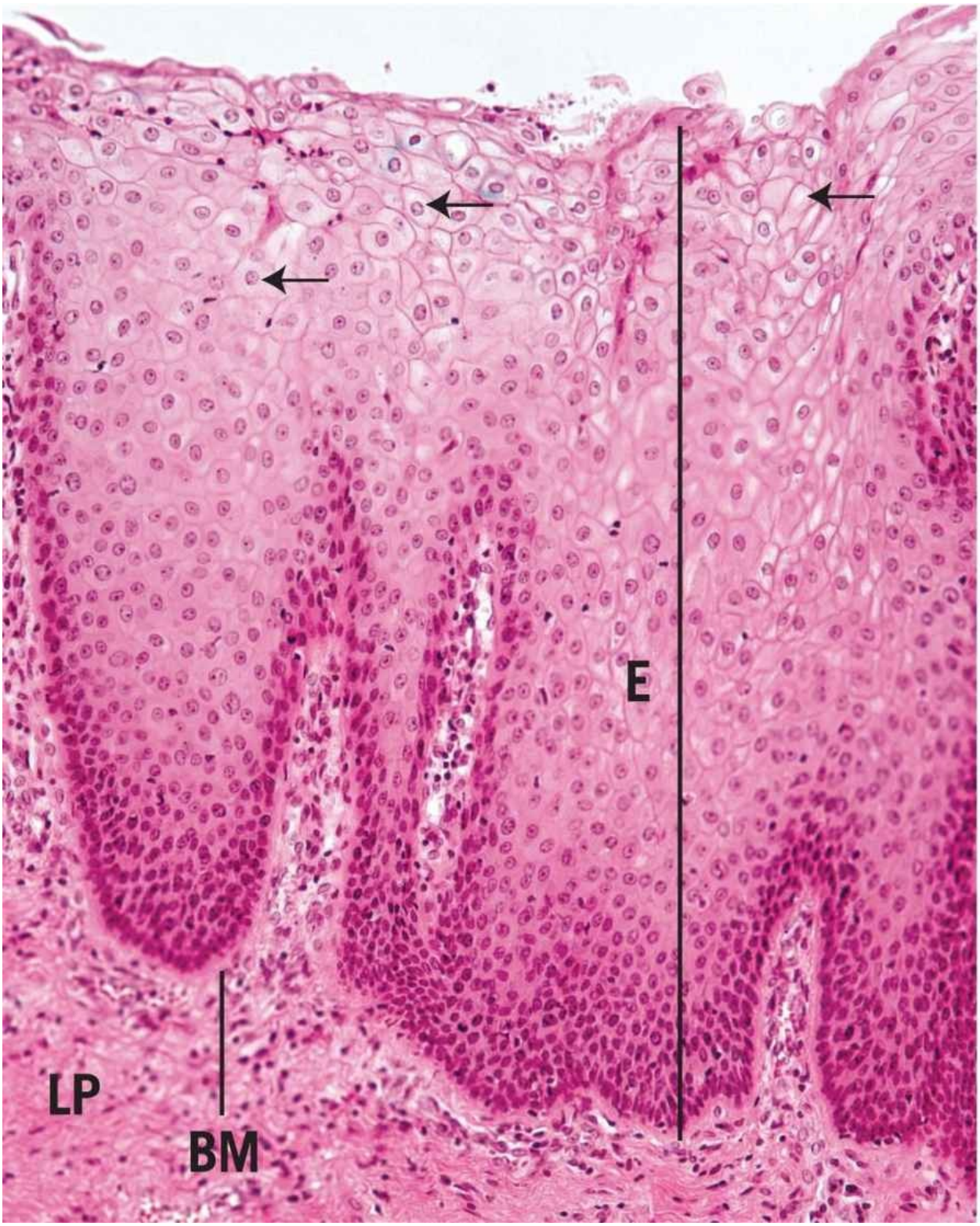

FIGURE 4

Summary of Histological Organization

I. OVARY

A. Cortex

The **cortex** of the **ovary** is covered by a modified mesothelium, the **germinal epithelium**. Deep to this simple cuboidal to simple squamous epithelium is the **tunica albuginea**, the fibrous connective tissue capsule of the ovary. The remainder of the ovarian connective tissue is more cellular and is referred to as the **stroma**. The cortex houses ovarian **follicles** in various stages of development.

1. Primordial Follicles

Primordial follicles consist of a **primary oocyte** surrounded by a single layer of flattened **follicular** (**granulosa**) **cells**.

2. Primary Follicles

a. Unilaminar Primary Follicles

Consist of a **primary oocyte** surrounded by a single layer of cuboidal **follicular cells**.

b. Multilaminar Primary Follicles

Consist of a **primary oocyte** surrounded by several layers of **follicular cells**. The **zona pellucida** is visible. The **theca interna** is beginning to be organized.

3. Secondary (Vesicular) Follicle

The **secondary follicle** is distinguished from the primary multilaminar follicle by its larger size, by a well-established **theca interna** and **theca externa**, and especially by the presence of **follicular fluid** in small cavities formed from intercellular spaces of the **follicular cells**. These fluid-filled cavities are known as **Call-Exner bodies**.

4. Graafian (Mature) Follicles

The **graafian follicle** is very large; the Call-Exner bodies have coalesced into a single space, the **antrum**, filled with **follicular fluid**. The wall of the antrum is referred to as the **membrana granulosa**, and the region of the oocyte and follicular cells jutting into the antrum is the **cumulus oophorus**. The single layer of follicular cells immediately surrounding the oocyte is the **corona radiata**. Long apical processes of these cells extend into the **zona pellucida**. The **theca interna** and **theca externa** are well developed; the former displays numerous cells and capillaries, whereas the latter is less cellular and more fibrous.

5. Atretic Follicles

Atretic follicles are in the state of degeneration. They are characterized in later stages by the presence of **fibroblasts** in the follicle and a degenerated oocyte.

B. Medulla

The **medulla** of the ovary is composed of a relatively loose fibroelastic connective tissue housing an extensive **vascular** supply, including spiral arteries and convoluted veins.

C. Corpus Luteum

Subsequent to the extrusion of the **secondary oocyte** with its attendant **follicular cells**, the remnant of the **graafian follicle** becomes partly filled with blood and is known as the **corpus hemorrhagicum**. Cells of the **membrana granulosa** are transformed into large **granulosa lutein cells**. Moreover, the cells of the **theca interna** also increase in size to become **theca lutein cells**, although they remain smaller than the **granulosa lutein cells**.

D. Corpus Albicans

The **corpus albicans** is a **corpus luteum** that is in the process of involution and hyalinization. It becomes fibrotic, with few **fibroblasts** among the intercellular materials. Eventually, the corpus albicans will become **scar tissue** on the ovarian surface.

II. GENITAL DUCTS

A. Oviduct

1. Mucosa

The **mucosa** of the oviduct is highly folded in the **infundibulum** and **ampulla**. It is composed of a loose, cellular connective tissue, **lamina propria**, and a **simple columnar epithelial** lining. The epithelium is composed of **peg cells** and **ciliated cells**.

2. Muscularis

The **muscle coat** is composed of an **inner circular** and an **outer longitudinal smooth muscle layer**.

3. Serosa

The oviduct is invested by a **serosa**.

B. Uterus

1. Endometrium

The **endometrium** is subdivided into a **basal** and a **functional layer**. It is lined by a **simple columnar epithelium**. The **lamina propria** varies with the phases of the menstrual cycle.

a. Follicular Phase (proliferative phase)

The **glands** are straight and display mitotic figures, and the helical arteries grow into the functional layer.

b. Luteal Phase (secretory phase)

Glands become tortuous, and the **helical arteries** become coiled. The **lumina** of the glands accumulate **secretory products**. **Fibroblasts** enlarge and accumulate glycogen.

c. Menstrual Phase

The **functional layer** is desquamated, and the lamina propria displays extravasated blood.

2. Myometrium

The **myometrium** is thick and consists of three poorly delineated **smooth muscle** layers: **inner longitudinal**, **middle circular**, and **outer longitudinal**.

During pregnancy, the myometrium increases in size as a result of hypertrophy of existing muscle cells and the accumulation of new smooth muscle cells.

3. Serosa

Most of the uterus is covered by a **serosa**; the remainder is attached to surrounding tissues by an **adventitia**.

C. Placenta

1. Decidua Basalis

The **decidua basalis**, the maternally derived **endometrial layer**, is characterized by the presence of large, glycogen-rich **decidual cells**. **Coiled arteries** and straight **veins** open into the labyrinth-like **intervillous spaces**.

2. Chorionic Plate and Villi

The **chorionic plate** is a region of the **chorionic sac** of the fetus from which **chorionic villi** extend into the intervillous spaces of the **decidua basalis**. Each villus has a core of **fibromuscular connective tissue** surrounding **capillaries** (derived from the umbilical vessels). The villus is covered by **trophoblast cells**. During the first half of pregnancy, there are two layers of trophoblast cells, an inner cuboidal layer of **cytotrophoblasts**, and an outer layer of **syncytiotrophoblasts**. During the second half of pregnancy, only the **syncytiotrophoblasts** remain. However, at points where chorionic villi are anchored into the decidua basalis, **cytotrophoblasts** are present.

D. Vagina

1. Mucosa

The vagina is lined by a **stratified squamous nonkeratinized epithelium**. The **lamina propria**, composed of a **fibroelastic connective tissue**, possesses no glands. The **mucosa** is thrown into longitudinal folds known as **rugae**.

2. Submucosa

The **submucosa** is also composed of a fibroelastic type of connective tissue housing numerous blood vessels.

3. Muscularis

The **muscularis** is composed of interlacing bundles of **smooth muscle** fibers.

Near its external orifice, the vagina is equipped with a **skeletal muscle sphincter**.

4. Adventitia

The vagina is connected to surrounding structures via its **adventitia**.

E. Mammary Glands

1. Resting Gland

The **resting gland** is composed mainly of **dense irregular collagenous connective tissue** interspersed with lobules of **adipose tissue** and numerous **ducts**. Frequently, at the blind ends of ducts, **buds of alveoli** and attendant **myoepithelial cells** are present.

2. Lactating Gland

The **mammary gland** becomes active during pregnancy and lactation. The expanded **alveoli** that form numerous **lobules** are composed of **simple cuboidal cells**, resembling the thyroid gland. However, the presence of **ducts** and **myoepithelial cells** provides distinguishing characteristics. **Alveoli** and the **lumen** of the ducts may contain a fatty secretory product.

3. Areola and Nipple

The **areola** is composed of thin, **pigmented epidermis** displaying large **apocrine areolar glands**. Additionally, **sweat** and large **sebaceous glands** are also present. The **dermis** presents numerous **smooth muscle fibers**. The **nipple** possesses several minute pores representing the distal ends of **lactiferous ducts**. These ducts arise from **lactiferous sinuses**, enlarged reservoirs at the base of the nipple. The **epidermis** covering the nipple is thin, and the dermis is richly supplied by **smooth muscle fibers** and **nerve endings**. Although the nipple possesses no hair follicles or sweat glands, it is richly endowed with **sebaceous glands**.

CHAPTER 18

MALE REPRODUCTIVE SYSTEM

CHAPTER OUTLINE

GRAPHICS

Graphic 18-1	Male Reproductive System p. 514
Graphic 18-2	Spermiogenesis p. 515

TABLES

Table 18-1	Functions of Sertoli Cells p. 509

PLATES

Plate 18-1	Testis p. 516
Figure 1	Testis
Figure 2	Testis. Seminiferous tubules
Figure 3	Testis. Seminiferous tubule
Figure 4	Testis. Seminiferous tubule
Plate 18-2	Testis and Epididymis p. 518
Figure 1	Interstitial cells. Testis
Figure 2	Rete testis. Human
Figure 3	Ductuli efferentes. Human
Figure 4	Ductus epididymis
Plate 18-3	Epididymis, Ductus Deferens, and Seminal Vesicle p. 520
Figure 1	Ductus epididymis
Figure 2	Ductus deferens
Figure 3	Seminal vesicle. Human
Figure 4	Seminal vesicle
Plate 18-4	Prostate, Penis, and Urethra p. 522
Figure 1	Prostate gland
Figure 2	Prostate gland
Figure 3	Penis. Human x.s.
Figure 4	Urethra. Human
Plate 18-5	Epididymis. Electron Microscopy (EM) p. 524
Figure 1	Epididymis (EM)
Review Plate 18-1 p. 526	
Figure 1	Testis. Human. Paraffin section
Figure 2	Testis. Human. Paraffin section
Figure 3	Testis. Human. Paraffin section
Figure 4	Testis. Human. Paraffin section
Review Plate 18-2 p. 528	
Figure 1	Prostate gland young. Human. Paraffin section
Figure 2	Prostate gland old. Human. Paraffin section
Figure 3	Seminal vesicle. Human. Paraffin section
Figure 4	Ductus deferens. Human. Paraffin section

The male reproductive system (see Graphic 18-1) consists of the two testes (the male gonads), a system of genital ducts, accessory glands, and the penis. The male reproductive system functions in the formation of spermatozoa, the elaboration of male sex hormones, and the delivery of male gametes into the female reproductive tract. The penis also houses the urethra and, therefore, also functions in picturation.

Testes

Each **testis** is an oval structure housed in its separate compartment within the scrotum. The **tunica albuginea**, the fibromuscular connective tissue capsule of the testis, is thickened at the **mediastinum testis**, from which septa are derived to subdivide the testis into approximately 250 small, incomplete compartments, known as the **lobuli testis**.

Each lobule houses one to four highly tortuous **seminiferous tubules** that function in the production of **spermatozoa**. The lumen of each seminiferous tubule is lined by a **seminiferous epithelium** several cell layers thick and sits on a basement membrane that separates it from the surrounding connective tissue known as the **tunica propria**. The cells of the seminiferous epithelium that contact the basement membrane are the **Sertoli cells** and three types of spermatogonia that are responsible for the process of spermatogenesis, namely, **dark type A**, **pale type A**, and **type B spermatogonia**. Type B spermatogonia divide by *mitotic* activity to produce primary **spermatocytes**. These diploid primary spermatocytes enter the **first *meiotic* division**, forming **secondary spermatocytes** that, by completing the **second *meiotic* division**, give rise to haploid **spermatids**. Subsequent to shedding much of their cytoplasm, reorganizing their organelle population, and acquiring certain specialized organelles, spermatids become **spermatozoa**, the **male gamete** (see Graphic 18-2). All of these differentiating cells are supported by Sertoli cells both physically and nutritionally. Moreover, occluding junctions between adjacent Sertoli cells partition the lumen of the seminiferous tubule into two concentric compartments, the inner **adluminal compartment** (which includes the center of the lumen) and the outer **basal compartment**, thereby establishing a **blood-testis barrier** that protects the developing germ cells and spermatozoa from an autoimmune response. Of the developing germ cells, only the spermatogonia occupy the basal compartment because as the primary spermatocyte forms it migrates into the adluminal compartment and further development occurs in that compartment.

The connective tissue surrounding the seminiferous tubules houses, in addition to neural and vascular elements, small clusters of **androgen-producing endocrine cells**, the **interstitial cells of Leydig** that produce the male sex hormone **testosterone** (which makes spermatogenesis possible), and **insulin-like factor** (which sustains spermatogenic cells by shielding them from entering apoptosis).

Genital Ducts

A system of **genital ducts** conveys the spermatozoa and the fluid component of the semen to the outside.

- The **seminiferous tubules** are connected by short straight tubules, the **tubuli recti**, to the **rete testis**, which is composed of labyrinthine spaces located in the **mediastinum testis**.
- From here, spermatozoa enter the first part of the epididymis, the 15 to 20 **ductuli efferentes** that lead into the **ductus epididymis**. During their sojourn in the epididymis, spermatozoa mature.
    - The head of the epididymis is composed of the ductuli efferentes, whereas the body and tail consist of the ductus epididymis, a structure that is 5 m in length.
    - The wall of the epididymis is composed of a **smooth muscle coat** surrounding a loose connective tissue and a **pseudostratified stereociliated epithelium** that lines the lumen, where the epithelium is separated from the connective tissue by a basement membrane.
    - The epithelium is composed of short regenerative **basal cells** and tall **principal cells**.
        - The **principal cells** sport stereocilia (long, nonmotile microvilli). Principal cells phagocytose cytoplasmic remnants from spermiogenesis, phagocytose luminal fluid, and synthesize and release **surface-activated decapacitation factor (glycerophosphocholine)**.
- Spermatozoa become **motile** near the end of the body of the epididymis.
- The head of spermatozoa picks up **surface-activated decapacitation factor** from the fluid present in the lumen of the epididymis, which prevents them from being able to fertilize an ovum until that factor is removed from their plasma membrane in the female genital tract.

The **ductus deferens (vas deferens)** is the continuation of the tail of the epididymis (Graphic 18–1). This thick, muscular structure passes through the inguinal canal, as a part of the spermatic cord, to gain access to the abdominal cavity.

- Just prior to reaching the prostate gland, the **seminal vesicle** empties its secretions into the ductus deferens, which terminates at this point.
- The continuation of the ductus deferens, known as the **ejaculatory duct**, enters the **prostate gland**, which delivers its secretory product into the

ejaculatory duct.

    - The right and left **ejaculatory ducts** empty into the **urethra**, which conveys both urine and **semen** to the outside.
- The urethra, which passes through the length of the penis, has three regions: prostatic, membranous, and cavernous (spongy) portions.

Accessory Glands

The three **accessory glands** of the male reproductive system, which supply the fluid component of semen, are the two **seminal vesicles** and the **prostate gland**. Additionally, a pair of small **bulbourethral glands** delivers their viscous secretion into the cavernous (spongy) urethra to lubricate that structure.

- Each seminal vesicle, a long, narrow gland that is highly folded on itself, produces a rich, nutritive substance with a characteristic yellow color.
- The prostate gland is composed of numerous individual glands that surround, and whose ducts pierce, the wall of the urethra. These glands are distributed in three regions of the prostate and are, therefore, categorized as mucosal, submucosal, and external (main) prostatic glands.
    - The secretion of the prostate gland is a whitish, thin fluid containing **fibrinolysin**, **citric acid**, **serine protease** (**prostate-specific antigen**, **PSA**), and **acid phosphatase**.
    - Prostatic concretions are frequently present in the lumina of the prostate gland.

Penis

The **penis**, the male organ of copulation, is normally in the flaccid state. During erotic stimulation, however, its three cylindrical bodies of erectile tissues, the two **corpora cavernosa** and the single **corpus spongiosum**, become distended with blood. The fluid turgid pressure within the vascular spaces of the erectile tissues greatly enlarges the penis, causing it to become erect and hard. Subsequent to ejaculation or the termination of erotic stimulation, detumescence follows and the penis returns to its flaccid state.

Histophysiology

I. SERTOLI CELL FUNCTIONS

Sertoli cells sit on the basement membrane of the seminiferous tubule and form **zonulae occludentes** with one another, thus separating the lumen of the seminiferous tubule into an outer **basal compartment** and an inner **adluminal compartment**. By doing so, they isolate the adluminal compartment from connective tissue elements and thus protect the developing sperm cells from an autoimmune response by the immune system (Table 18-1).

Table 18-1 Functions of Sertoli Cells

During Gestation	After Puberty
Synthesize and release antimüllerian hormone (müllerian-inhibiting factor) to suppress the formation of the female genital system and support the development of the male genital system	Physical and nutritional support of developing germ cells Synthesize and release ABP Establish blood–testis barrier Phagocytose cytoplasm shed during spermiogenesis Synthesize and release the hormone inhibin, which prevents the release of FSH by the adenohypophysis Synthesize and release the hormone activin, which prompts the release of FSH by the adenohypophysis Synthesize and release the apoprotein testicular transferrin that functions in transferring iron from serum transferrin to the developing gametes Secrete fructose-rich medium to provide nutrients for spermatozoa released into the male genital ducts

ABP, androgen-binding protein; FSH, follicle-stimulating hormone.

Prompted by follicle-stimulating hormone (**FSH**) secreted by the anterior pituitary gland, Sertoli cells secrete **androgen-binding protein (ABP)**, which binds **testosterone** and **dihydrotestosterone**, and the complex enters the lumen of the seminiferous tubules, where it is maintained at a sufficiently high threshold level to permit spermatogenesis to occur. These cells also secrete the hormone **inhibin**, which blocks the release of FSH, and **activin**, which enhances the release of FSH, both via a biofeedback mechanism. Additionally, Sertoli cells also manufacture an apoprotein, called **testicular transferrin**, that transfers iron from serum transferrin to the developing gametes.

Spermatocytes, spermatids, and spermatozoa are physically and metabolically **supported** by Sertoli cells. Moreover, cytoplasm discarded during **spermiogenesis** is **phagocytosed** by Sertoli cells. Sertoli cells also secrete a

fructose-rich fluid that supports spermatozoa and provides a fluid medium for their transport through the seminiferous tubules and the genital ducts.

During embryonic development, fetal Sertoli cells produce **antimüllerian hormone (müllerian-inhibiting factor)**, which prevents the development of the müllerian duct, thus ensuring the development of a male rather than a female embryo. Additionally, the presence of dihydrotestosterone in the fetus encourages the development of male genitalia, whereas in its absence, the default female genitalia will develop even if the chromosomal complement calls for a male gender.

II. SPERMATOGENESIS

Spermatogenesis, the process of producing haploid male gametes, has three phases:

- **spermatocytogenesis** (the maturation of spermatogonia into primary spermatocytes),
- **meiosis** (the process of cell division that reduces the diploid primary spermatocyte to a haploid spermatid), and
- **spermiogenesis** (the transformation of a haploid spermatid to a haploid spermatozoon).

The process of spermatogenesis is dependent on several hormones, including **luteinizing hormone (LH)**, **prolactin**, and **FSH** from the adenohypophysis (see Graphic 18-2). Prolactin induces the interstitial cells of Leydig to express and increased number of LH receptors. Once LH binds to its receptors on the Leydig cells, these cells secrete **testosterone**, and **FSH** causes Sertoli cells to release **androgen-binding protein (ABP)**. ABP maintains a high enough concentration of testosterone in the seminiferous epithelium for spermatogenesis to occur. Testosterone acts as a **negative feedback** for LH release, and **inhibin**, produced by Sertoli cells, inhibits the release of FSH, whereas **activin**, also produced by Sertoli cells, enhances FSH release. For spermatogenesis to proceed normally, the testes must be maintained at 35°C, a temperature that is slightly below normal body temperature.

Spermatogenesis occurs in a cyclic but asynchronous fashion along the length of the seminiferous tubule. These **cycles of the seminiferous epithelium** consist of repeated aggregates of cells in varying stages of development. Each aggregate is composed of groups of cells that are connected to one another by cell processes referred to as **intercellular bridges**, forming a synchronized

syncytium that migrates toward the lumen of the seminiferous tubule as a unit. The three phases of spermatogenesis are spermatocytogenesis, meiosis, and spermiogenesis.

Spermatocytogenesis is a process involving *mitosis.*

- **Pale type A spermatogonia** divide to form two types of spermatogonia, more pale type A as well as **type B** spermatogonia, both of which are diploid.
- **Dark type A spermatogonia** represent a reserve population of cells that normally do not undergo cell division, but when they do, they form pale type A spermatogonia.

Type B spermatogonia divide via mitosis to form diploid **primary spermatocytes**. All spermatogonia are located in the **basal compartment**, whereas primary spermatocytes migrate into the **adluminal compartment**.

Meiosis phase starts when primary spermatocytes (**diploid cells**, **2N**) undergo the first meiotic division, forming two short-lived **secondary spermatocytes**. Secondary spermatocytes do not replicate their DNA but immediately start the second meiotic division, and each forms two **haploid (N) spermatids**.

Spermiogenesis (see Graphic 18-2) is the process of cytodifferentiation of the spermatids into spermatozoa and involves no cell division. Instead, the spermatid loses much of its cytoplasm (the discarded cytoplasm is phagocytosed by Sertoli cells), forms an **acrosomal granule**, a long **cilium**, and associated **outer dense fibers** and a **coarse fibrous sheath**. The **spermatozoon** that is formed and released into the lumen of the seminiferous tubule is **nonmotile** and is incapable of fertilizing an ovum. The spermatozoa remain immotile until they leave the epididymis. They become capable of fertilizing once they have been **capacitated** in the female reproductive system.

III. ERECTION AND EJACULATION

The **penis** during **copulation** delivers spermatozoa-containing **semen** to the female reproductive tract. It is also the excretory organ for urine. The penis is covered by skin and is composed of three **erectile bodies**, the two **corpora cavernosa** and the ventrally positioned **corpus spongiosum (urethrae)**.

Each erectile body, housing large endothelially lined **cavernous spaces**, is surrounded by a thick connective tissue capsule, the **tunica albuginea**.

- The erectile bodies are supplied by **helicine arteries** that are usually bypassed via arteriovenous shunts, maintaining the penis in a flaccid state.
- **Parasympathetic impulses** to these shunts cause vasoconstriction, directing blood into the helicine arteries whose smooth muscles become relaxed due to the local release of nitric oxide and thus blood flows into the cavernous spaces of the corpora cavernosa and corpus spongiosum.
- The erectile bodies (especially the corpora cavernosa) become engorged with blood, and the penis becomes **erect**.

Subsequent to ejaculation or in the absence of continued stimulation, parasympathetic stimulation ceases; blood flow to the helicine arteries is diminished; blood slowly leaves the cavernous spaces; and the penis returns to its flaccid condition.

- **Ejaculation** is the forceful expulsion of **semen** from the male reproductive tract.
    - The force required for ejaculation is derived from rhythmic contraction of the thick smooth muscle layers of the **ductus (vas) deferens** and the rapid contraction of the **bulbospongiosus muscle**.
- Each ejaculate is about 3.5 mL and contains between 200 and 400 million spermatozoa and is known as the **seminal fluid**.
- The accessory glands of the male reproductive system, the **prostate** and **bulbourethral glands**, as well as the **seminal vesicles** (and even the glands of Littré) contribute to the formation of the fluid portion of semen.
- Secretions of the bulbourethral glands lubricate the urethra, whereas secretions of the prostate assist the spermatozoa in achieving motility by neutralizing the acidic secretions of the ductus deferens and of the female reproductive tract.
- Energy for the spermatozoa is provided by fructose-rich secretions of the seminal vesicles.

CLINICAL CONSIDERATIONS

Cryptorchidism

Cryptorchidism is a developmental defect in which one or both testes fail to descend into the scrotum. When neither descends, it results in sterility because normal body temperature inhibits spermatogenesis. Usually, the condition can

be surgically corrected; however, the patient's sperm may be abnormal.

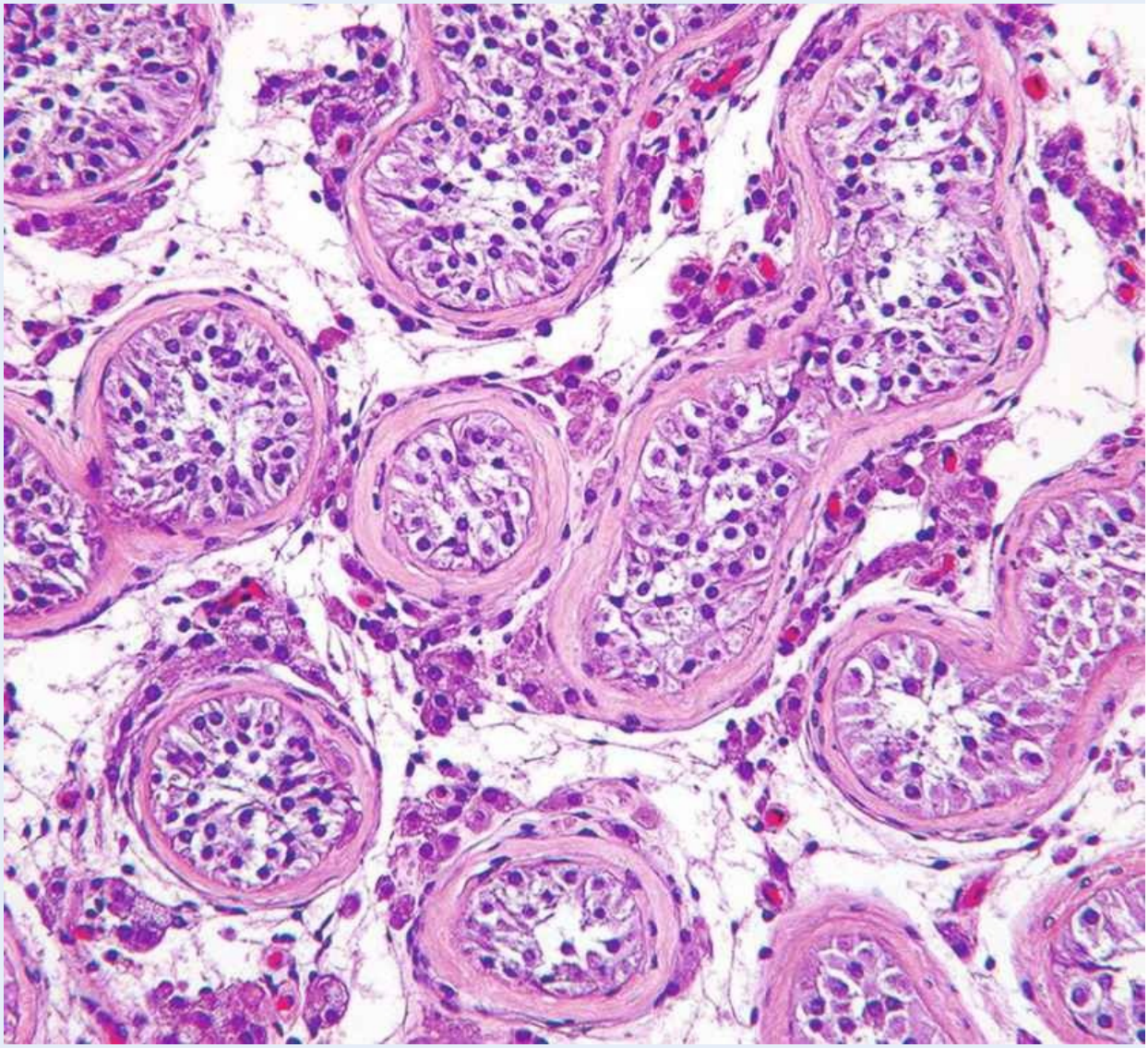

This figure is from the testis of a postpubertal patient demonstrating the absence of spermatogenesis in the seminiferous tubule as well as a very thick, hyalinized basement membrane. (Reprinted from Rubin E, Strayer DS, et al., eds. Rubin's Pathology. Clinicopathologic foundations of medicine, 7th ed. Baltimore: Lippincott Williams & Wilkins, 2014. p. 978, with permission.)

Vasectomy

Vasectomy is a method of sterilization that is performed by making a small slit in the wall of the scrotum through which the ductus deferens is severed.

A normal **ejaculate** averages about 3.5 mL of semen that contains 60 to 100 million spermatozoa per mL. It is interesting to note that about 20% of the

ejaculated spermatozoa are abnormal and 25% immotile. An individual producing less than 20 million spermatozoa per milliliter of ejaculate is considered **sterile**.

Benign Prostatic Hypertrophy

The prostate gland undergoes hypertrophy with age, resulting in benign prostatic hypertrophy (BPH), a condition that may constrict the urethral lumen resulting in difficulty in urination. At age 50, about 40% of the male population is affected, and at age 80, about 95% of the male population is affected by this condition.

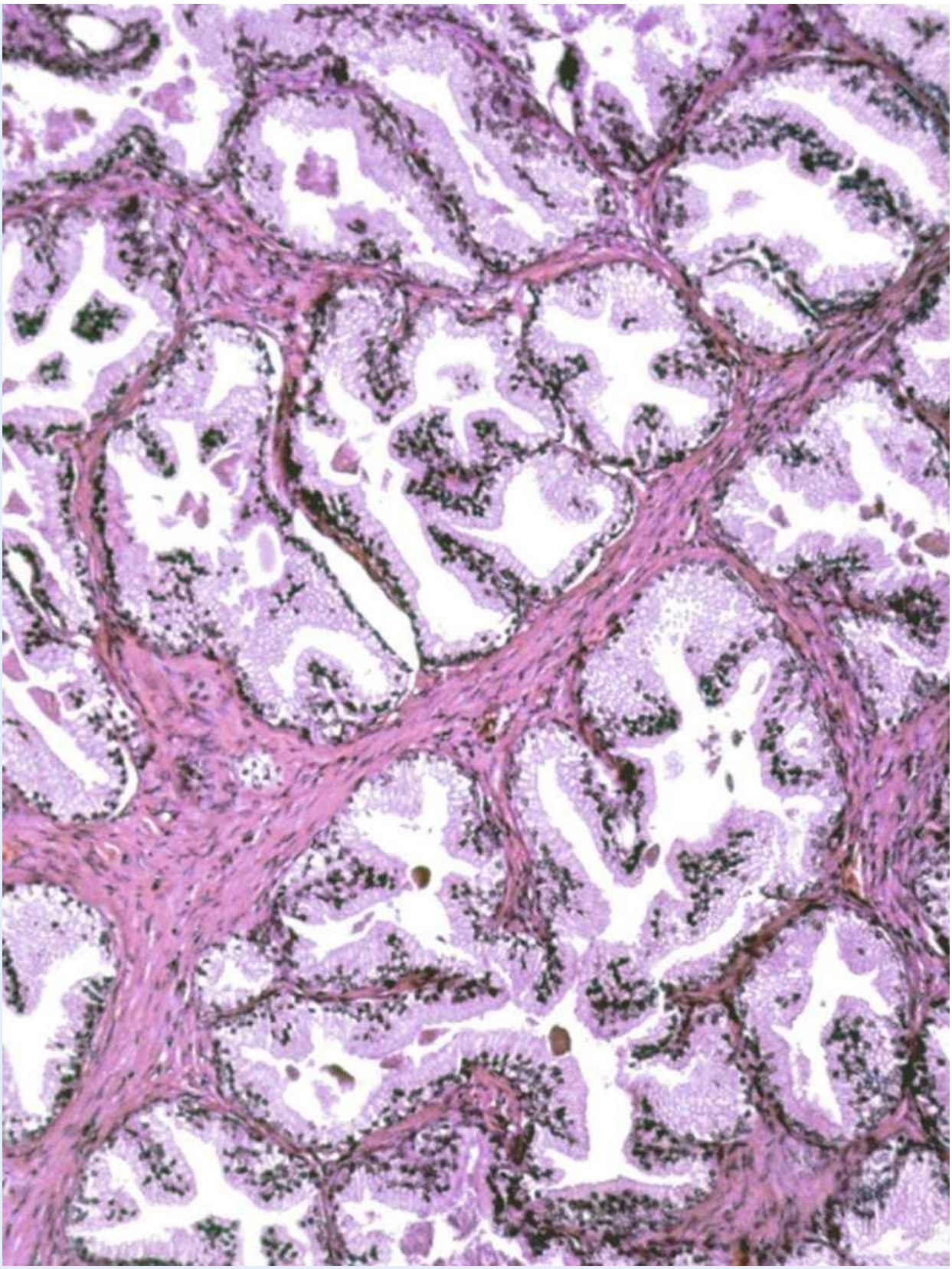

This photomicrograph is from a patient with nodular hyperplasia of the

prostate. Observe that the gland is displaying cellular hypertrophy of the epithelium whose folding, in places, partially occludes its lumen. (Reprinted from Rubin E, Strayer DS, et al., eds. Rubin's Pathology. Clinicopathologic Foundations of Medicine, 7th ed. Baltimore: Lippincott Williams & Wilkins, 2014. p. 989, with permission.)

Adenocarcinoma of the Prostate

Adenocarcinoma of the prostate affects about 30% of the male population over 75 years of age. Although this carcinoma is slow growing, it may metastasize to bone. Analysis of elevated levels of **prostate-specific antigen (PSA)** in the bloodstream is utilized as an early diagnostic test for prostatic cancer. Biopsy is required for accurate diagnosis.

Testicular Cancer

Testicular cancer affects mostly men younger than 40 years of age. It is discovered on palpation as a lump in the scrotum. If the lump is not associated with the testis, it is usually benign, whereas if it is associated with the testis it is usually malignant; therefore, a lump noticed on the testis, whether or not it is painful, should be examined by a physician. Frequently, individuals with testicular cancer present with elevated blood **alpha-fetoprotein** and **human chorionic gonadotropin** levels.

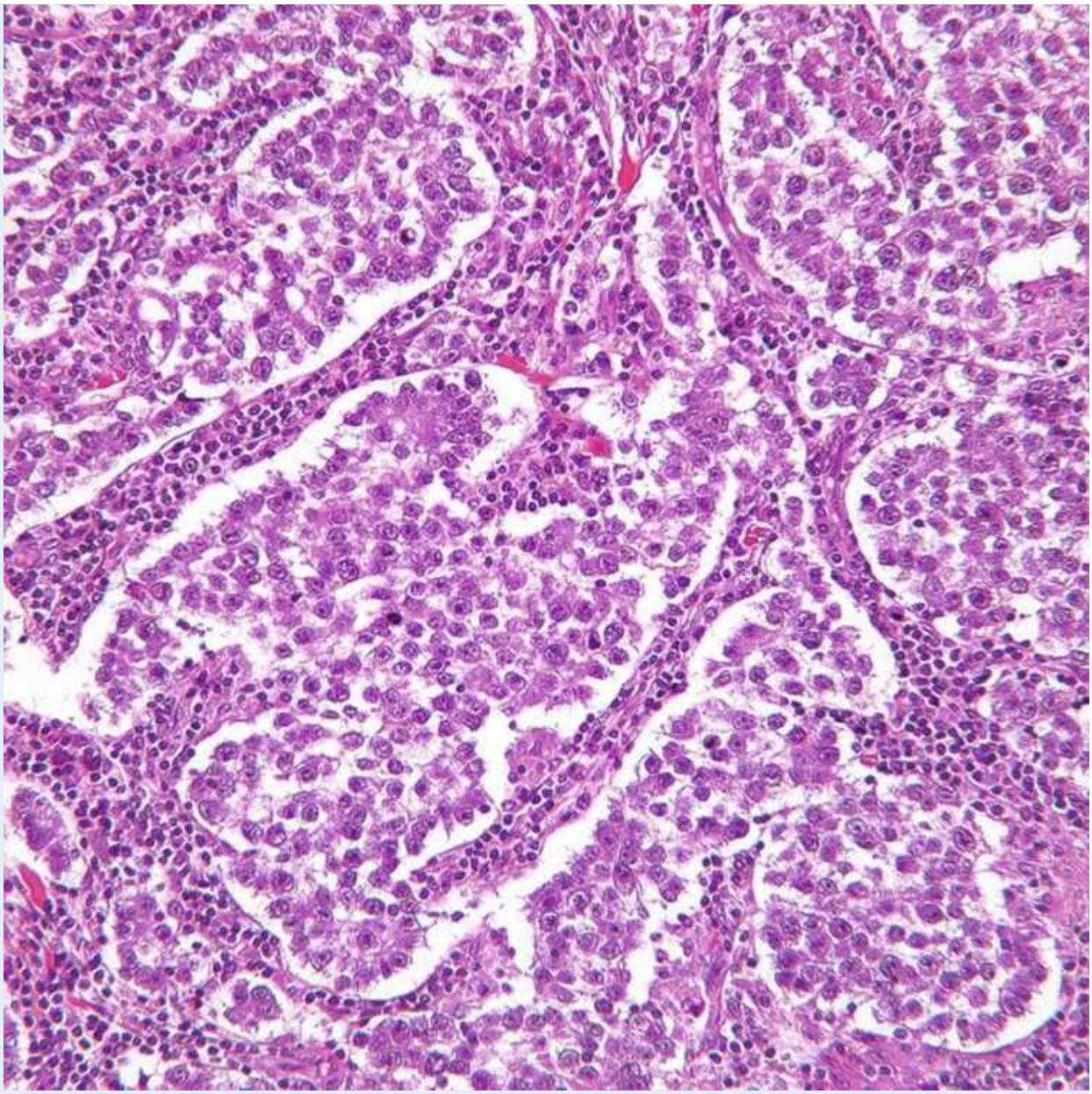

This figure is from the testis of a patient with a form of testicular cancer known as seminoma. Observe the clusters of tumor cells with large nuclei. These cells are enveloped by a connective tissue septa that appears quite cellular due to the lymphocytic infiltration. (Reprinted from Rubin E, Strayer DS, et al., eds. Rubin's Pathology. Clinicopathologic Foundations of Medicine, 7th ed. Baltimore: Lippincott Williams & Wilkins, 2014. p. 984, with permission.)

Balanoposthitis

Accumulation of a thick, yellowish-white exudate underneath the foreskin of uncircumcised men can be a breeding ground for yeast and bacteria that, if not

cleaned, may cause inflammation of the foreskin, known as **posthitis**, as well as inflammation of the glans penis, known as **balanitis**. When the two occur together, the condition is known as **balanoposthitis**. The condition may be accompanied by redness, pain, and itching as well as a swelling of the glans with a concomitant stricture of the urethra.

Phimosis

Phimosis, a tight foreskin that cannot easily be pulled over the glans penis, is a normal condition in uncircumcised infants, but in mature men, the condition can be very painful and may result in interference with urination and sexual activity. As the penis becomes erect, the foreskin cannot expand to accommodate the increase girth and may result in balanoposthitis and urinary tract infections. Circumcision can usually alleviate this condition.

GRAPHIC 18-1 Male Reproductive System

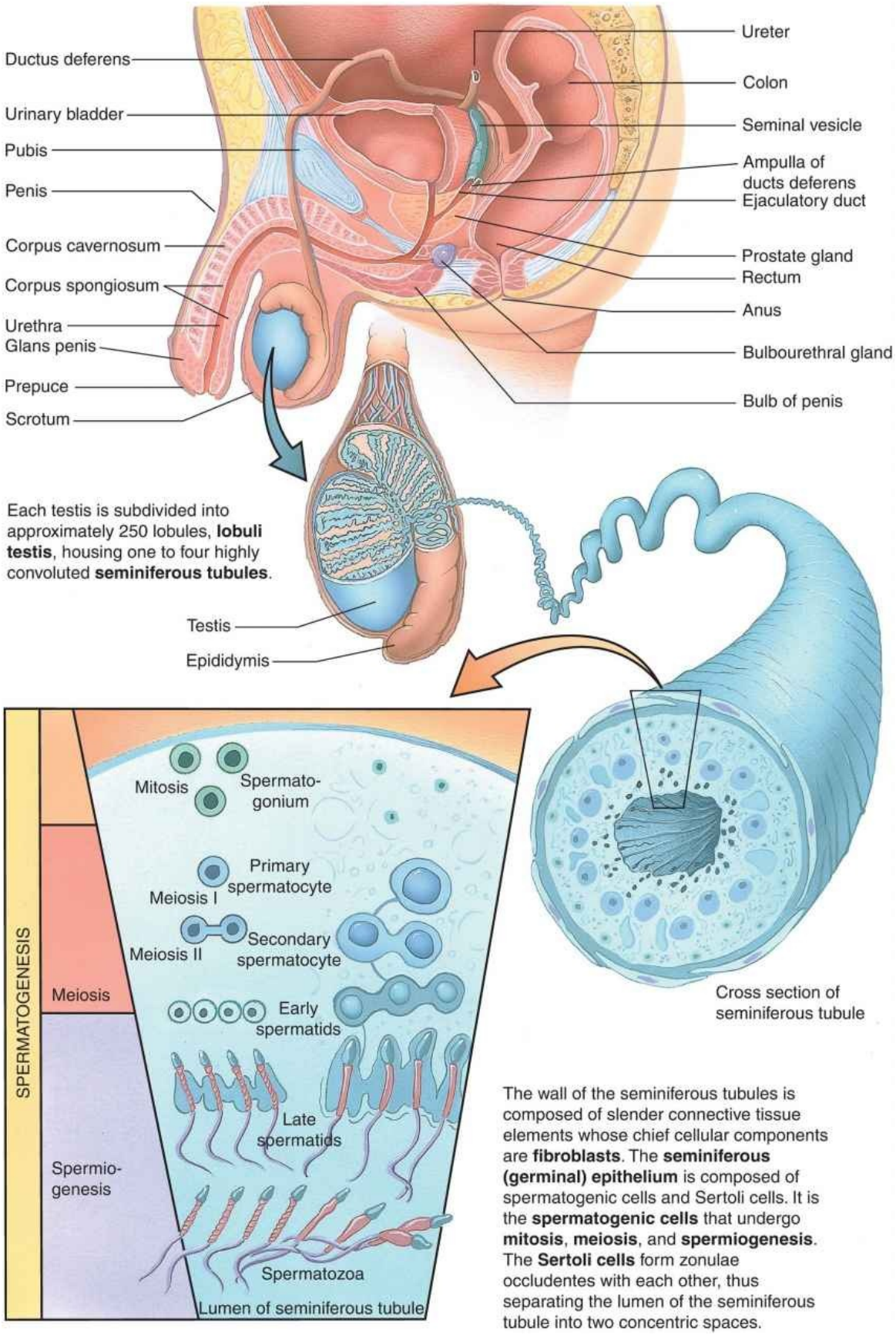

The wall of the seminiferous tubules is composed of slender connective tissue elements whose chief cellular components are **fibroblasts**. The **seminiferous (germinal) epithelium** is composed of spermatogenic cells and Sertoli cells. It is the **spermatogenic cells** that undergo **mitosis**, **meiosis**, and **spermiogenesis**. The **Sertoli cells** form zonulae occludentes with each other, thus separating the lumen of the seminiferous tubule into two concentric spaces.

GRAPHIC 18-2 Spermiogenesis

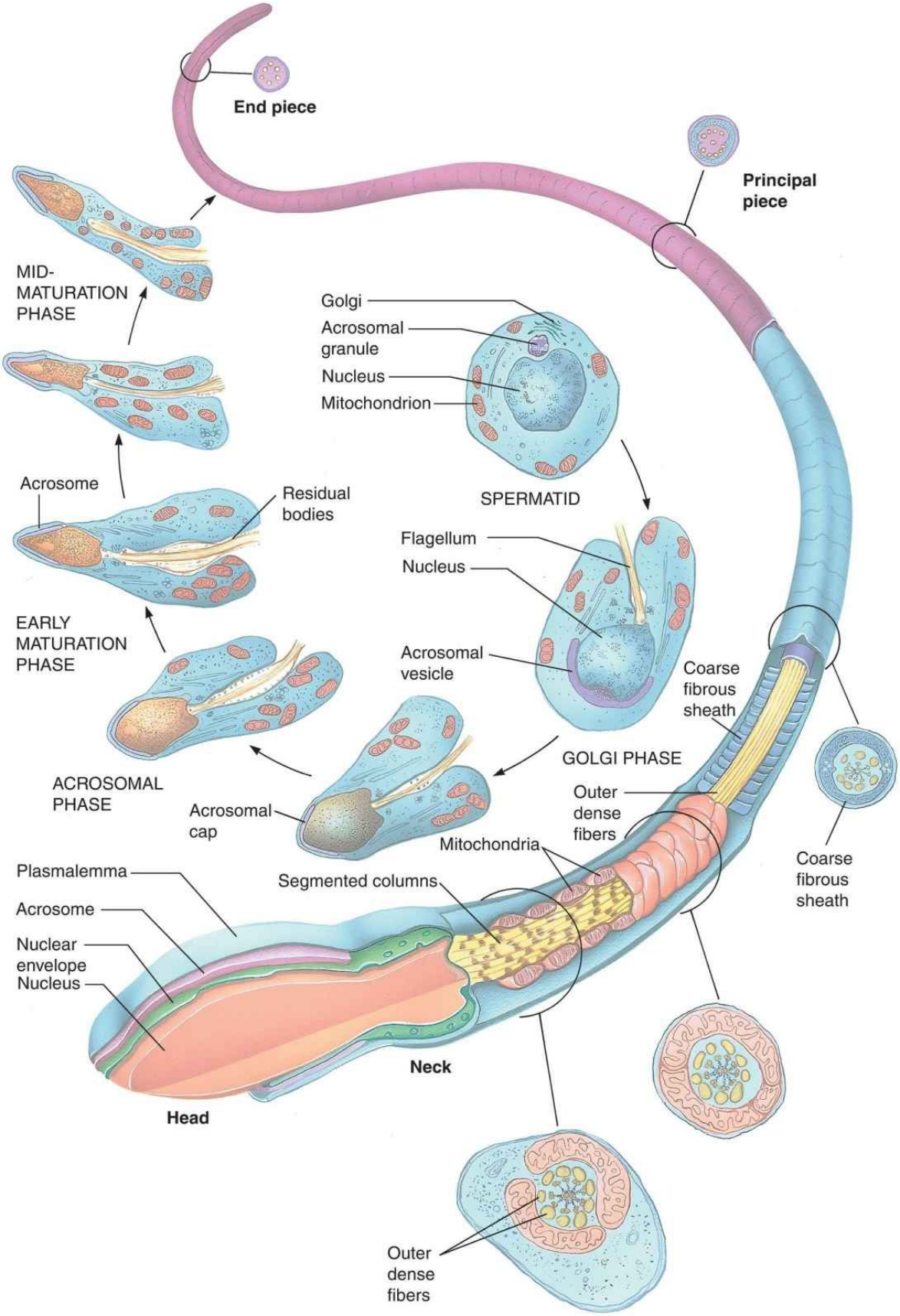
End piece
Principal piece
MID-MATURATION PHASE
Golgi
Acrosomal granule
Nucleus
Mitochondrion
Acrosome
Residual bodies
SPERMATID
Flagellum
Nucleus
EARLY MATURATION PHASE
Acrosomal vesicle
Coarse fibrous sheath
GOLGI PHASE
ACROSOMAL PHASE
Acrosomal cap
Outer dense fibers
Mitochondria
Coarse fibrous sheath
Plasmalemma
Segmented columns
Acrosome
Nuclear envelope
Nucleus
Neck
Head
Outer dense fibers

PLATE 18-1 Testis

FIGURE 1 Testis. Monkey. Plastic section. ×14.

This low-magnification photomicrograph of the testis displays its thick **tunica albuginea** (TA), as well as the slender **septa** (Se) that attach to it. Observe that sections of **seminiferous tubules** (ST) present various geometric profiles, attesting to their highly convoluted form. Note that each **lobule** (Lo) is densely packed with seminiferous tubules, and the connective tissue stroma (*arrows*) occupies the remaining space. A region similar to the *boxed area* is presented at a higher magnification in Figure 2.

FIGURE 2 Testis. Seminiferous tubules. Monkey. Plastic section. ×132.

This photomicrograph is a higher magnification of a region similar to the *boxed area* of Figure 1. Observe that the **tunica vasculosa** (TV) of the **tunica albuginea** (TA) is a highly vascular region (*arrows*) and that **blood vessels** (BV) penetrate the lobuli testis in connective tissue **septa** (Se). The walls of the **seminiferous tubules** (ST) are closely apposed to each other (*arrowheads*), although in certain regions the cellular **stroma** (St) is evident. Observe that the **lumen** (L) of the seminiferous tubule is lined by a stratified **seminiferous epithelium** (SE).

FIGURE 3 Testis. Seminiferous tubule. Monkey. Plastic section. ×540.

The adjacent walls of two **seminiferous tubules** (ST), in close proximity to each other, are composed of **myoid cells** (MC), **fibroblasts** (F), and fibromuscular **connective tissue** (CT). The stratified **seminiferous epithelium** (SE) is separated from the tubular wall by a basal membrane (*arrowheads*). **Spermatogonia** (Sg) and **Sertoli cells** (SC) lie on the basal membrane and are in the **basal compartment** (BC), whereas **primary spermatocytes** (PS), secondary

spermatocytes, **spermatids** (Sp), and **spermatozoa** (Sz) are in the **adluminal compartment** (AC). Observe that the **lumen** (L) of the seminiferous tubule contains spermatozoa as well as cellular debris discarded during the transformation of spermatids into spermatozoa. Compare the cells of the seminiferous epithelium with those of Figure 4.

FIGURE 4 Testis. Seminiferous tubule. Monkey. Plastic section. ×540.

Observe that the fibromuscular walls of the two tubular cross sections are very close to each other (*arrows*); however, in regions, **arterioles** (A) and **venules** (V) are evident. The **Sertoli cells** (SC) may be recognized by their pale nuclei and dense **nucleoli** (n). In comparing the **seminiferous epithelia** (SE) of the tubules in the right and left halves of this photomicrograph, as well as those of Figure 3, it should be noted that their cellular compositions are different, indicative of the cyclic stages of the seminiferous epithelium. Note also that three types of spermatogonia are recognizable by their nuclear characteristics: **dark spermatogonia A** (Ad) possessing dark, flattened nuclei; **pale spermatogonia A** (Ap) with flattened pale nuclei; and **spermatogonia B** (B) with round nuclei.

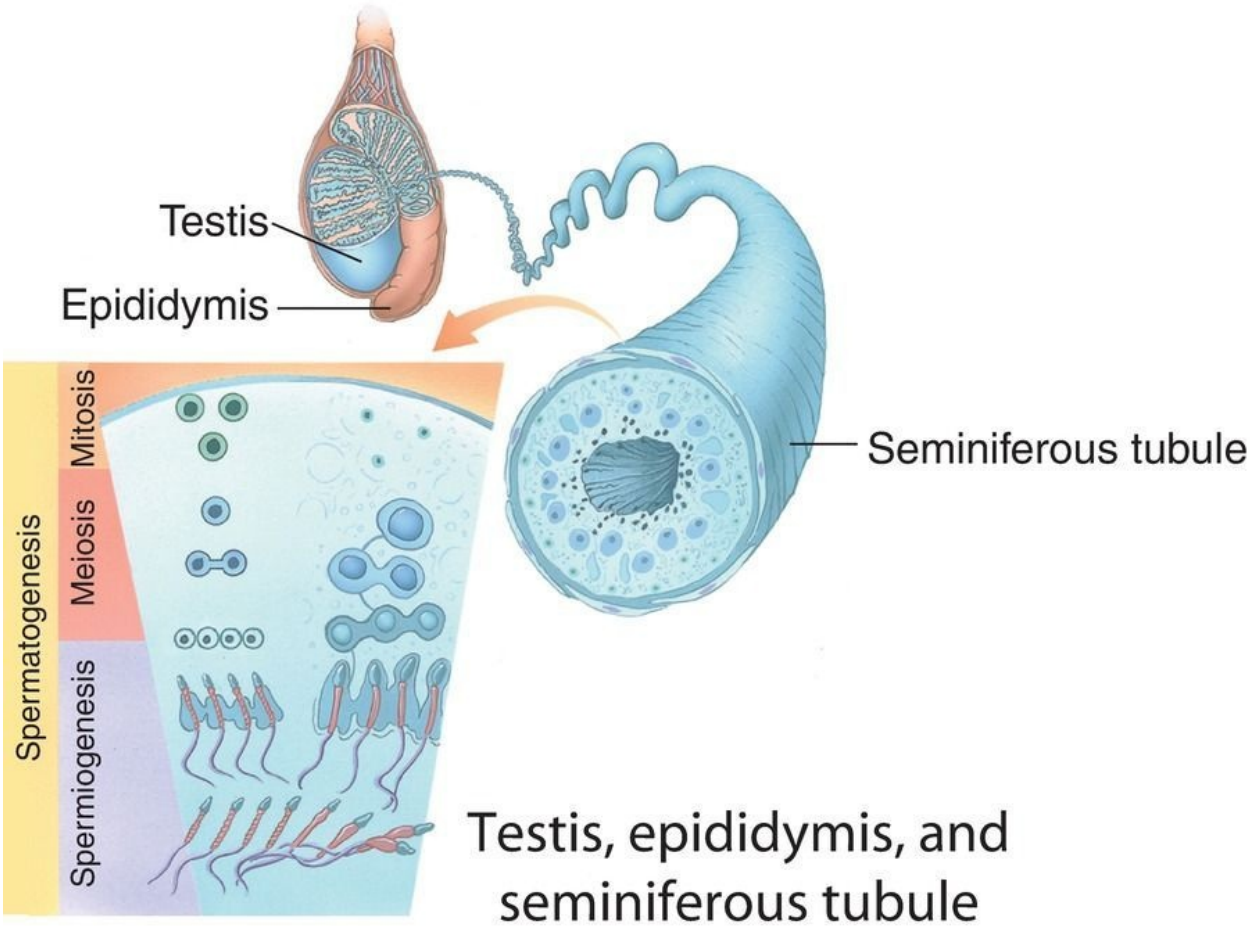

Testis, epididymis, and seminiferous tubule

KEY

A	arterioles	**F**	fibroblast	**Sg**	spermatogonia
AC	adluminal compartment	**L**	lumen	**Sp**	spermatid
		Lo	lobule	**ST**	seminiferous tubules
Ad	dark spermatogonia A	**MC**	myoid cell	**St**	stroma
Ap	pale spermatogonia A	**n**	nucleoli	**Sz**	spermatozoa
B	spermatogonia B	**PS**	primary spermatocyte	**TA**	tunica albuginea
BC	basal compartment	**SC**	Sertoli cell	**TV**	tunica vasculosa
BV	blood vessel	**SE**	seminiferous epithelium	**V**	venule
CT	connective tissue	**Se**	septum		

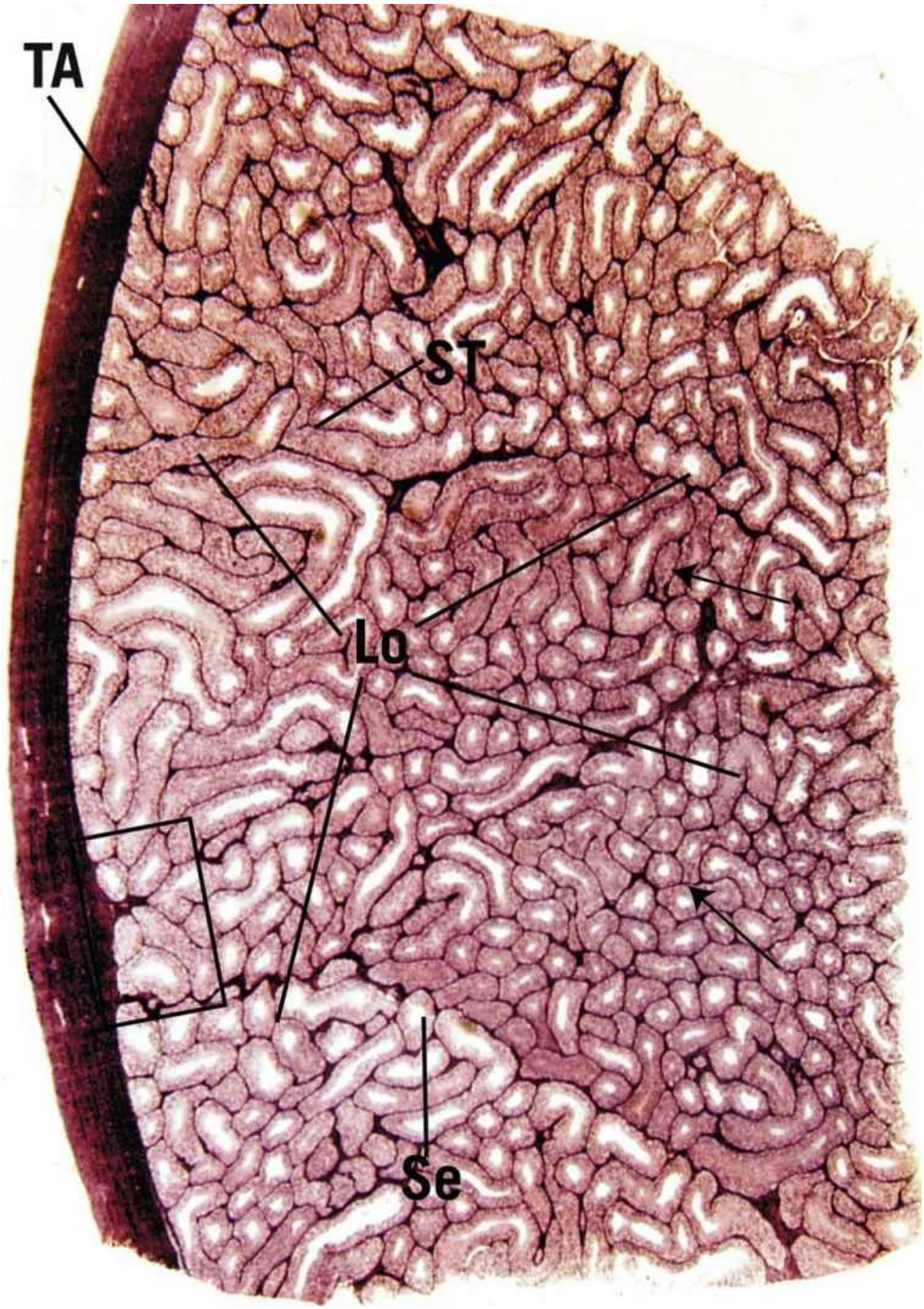
TA
ST
Lo
Se

FIGURE 1

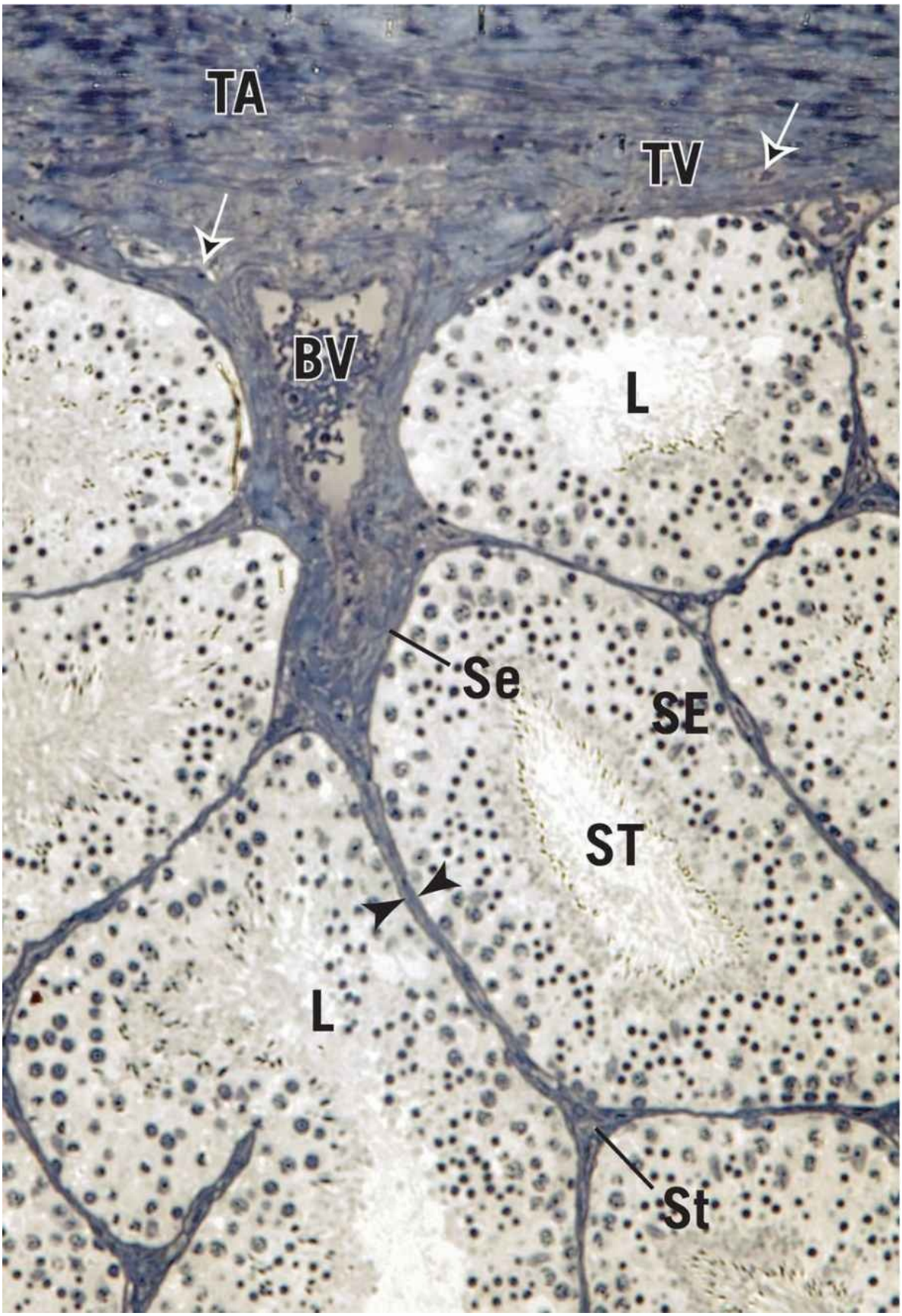
TA
TV
BV
L
Se
SE
ST
L
St

FIGURE 2

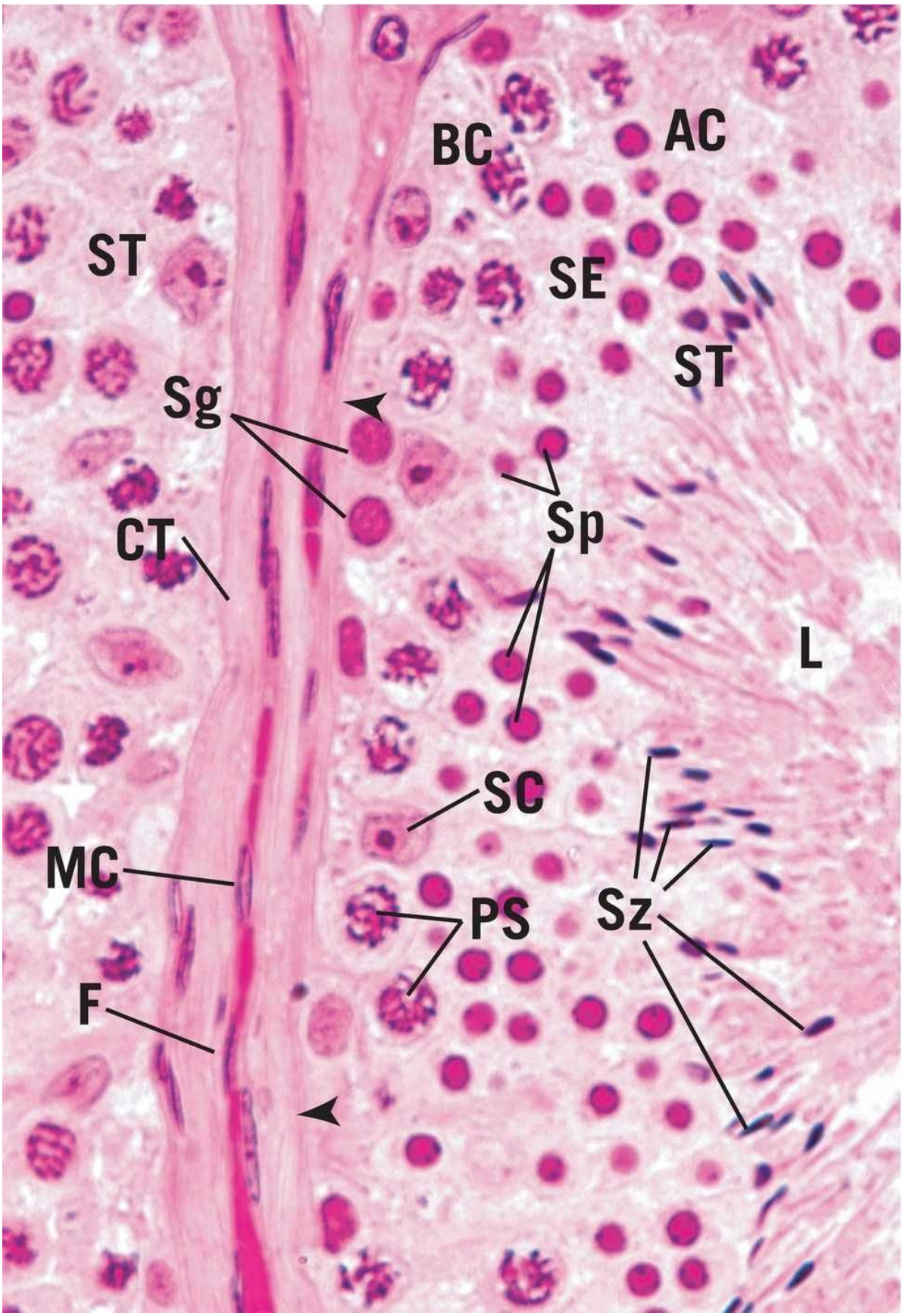
BC
AC
ST
SE
ST
Sg
Sp
CT
L
SC
MC
PS
Sz
F

FIGURE 3

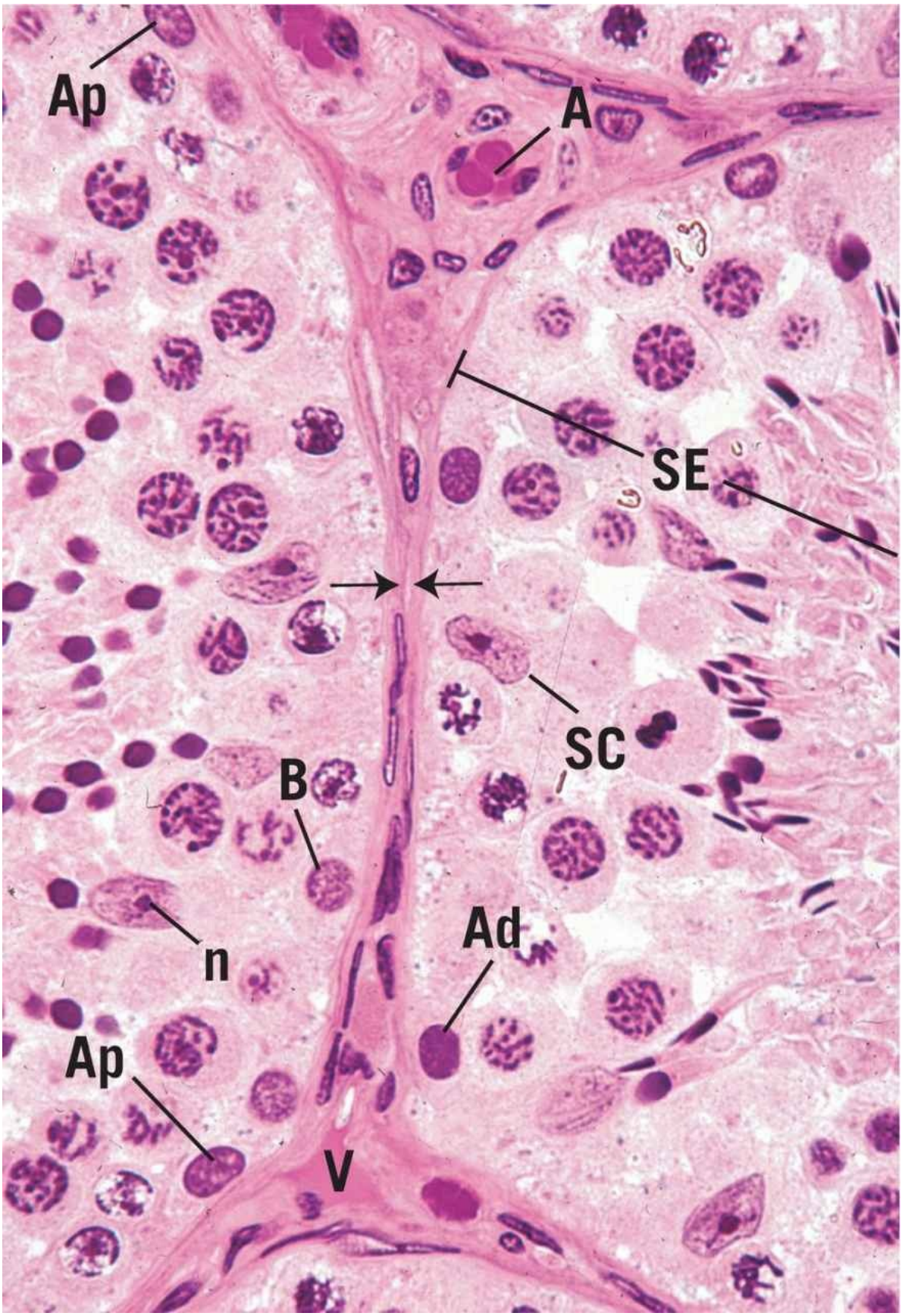
Ap
A
SE
SC
B
n
Ad
Ap
V

FIGURE 4

PLATE 18-2 Testis and Epididymis

FIGURE 1 Interstitial cells. Testis. Monkey. Plastic section. ×270.

The **stroma** (St) surrounding **seminiferous tubules** (ST) possesses a rich **vascular supply** (BV) as well as extensive **lymphatic drainage** (LV). Much of the vascular elements are associated with the endocrine cells of the testis, the **interstitial cells of Leydig** (IC), which produce testosterone. *Inset.* **Interstitial cells. Testis. Monkey. Plastic section.** ×540. The **interstitial cells** (IC), located in small clumps, are recognizable by their round-to-oval **nuclei** (N) and the presence of lipid (*arrow*) within their cytoplasm.

FIGURE 2 Rete testis. Human. Paraffin section. ×132.

The **rete testis** (RT), located in the **mediastinum testis** (MT), is composed of labyrinthine, anastomosing spaces lined by a simple cuboidal **epithelium** (Ep). The dense collagenous **connective tissue** (CT) of the mediastinum testis is evident, as are the profiles of **seminiferous tubules** (ST). Spermatozoa gain access to the rete testis via the short, straight **tubuli recti** (TR).

FIGURE 3 Ductuli efferentes. Human. Paraffin section. ×132.

The first part of the epididymis, the **ductuli efferentes** (De), receives **spermatozoa** (Sz) from the rete testis. The lumina of the ductuli are lined by a simple columnar **epithelium** (Ep), composed of tall and short cells, which are responsible for the characteristic fluted (uneven) appearance of these tubules. The thick fibroelastic **connective tissue** (CT) wall of the ductuli houses numerous smooth muscle cells (SM).

FIGURE 4 Ductus epididymis. Monkey. Plastic section. ×132.

The **ductus epididymis** (DE) may be distinguished from the ductuli efferentes with relative ease. Note that the **nuclei** (N) of the pseudostratified **epithelial lining** (Ep) are of two types, oval and round, whereas those of the ductuli are round. Observe that the lumen contains numerous **spermatozoa** (Sz) and that the epithelium sits on a basal lamina. The connective tissue wall of the ductus epididymis may be differentiated easily from its circularly arranged **smooth muscle coat** (SM).

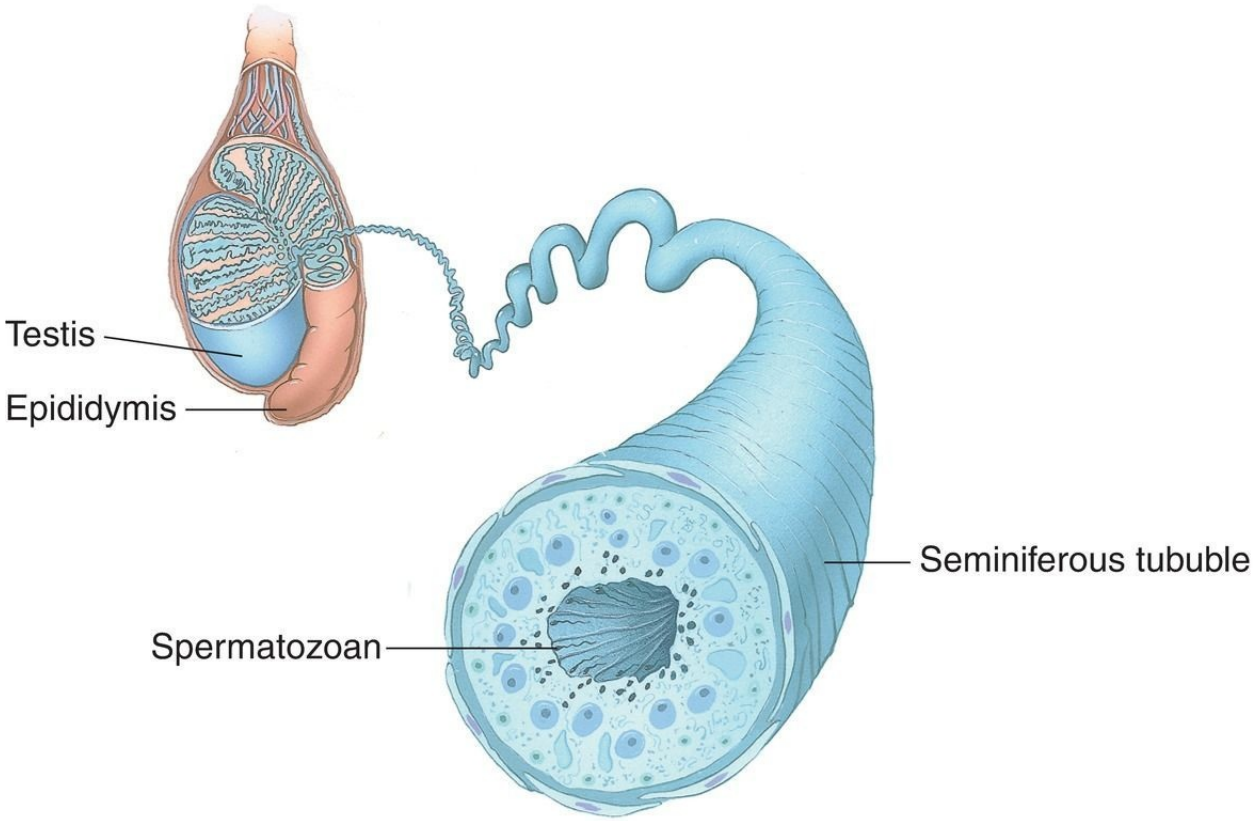

Testis, epididymis, and seminiferous tubule

KEY

BV	blood vessel	**IC**	interstitial cells of Leydig	**SM**	smooth muscle
CT	connective tissue	**LV**	lymphatic vessels	**ST**	seminiferous tubules
DE	ductus epididymis	**MT**	mediastinum testis	**St**	stroma
De	ductuli efferentes	**N**	nuclei	**Sz**	spermatozoa
Ep	epithelium	**RT**	rete testis	**TR**	tubuli recti

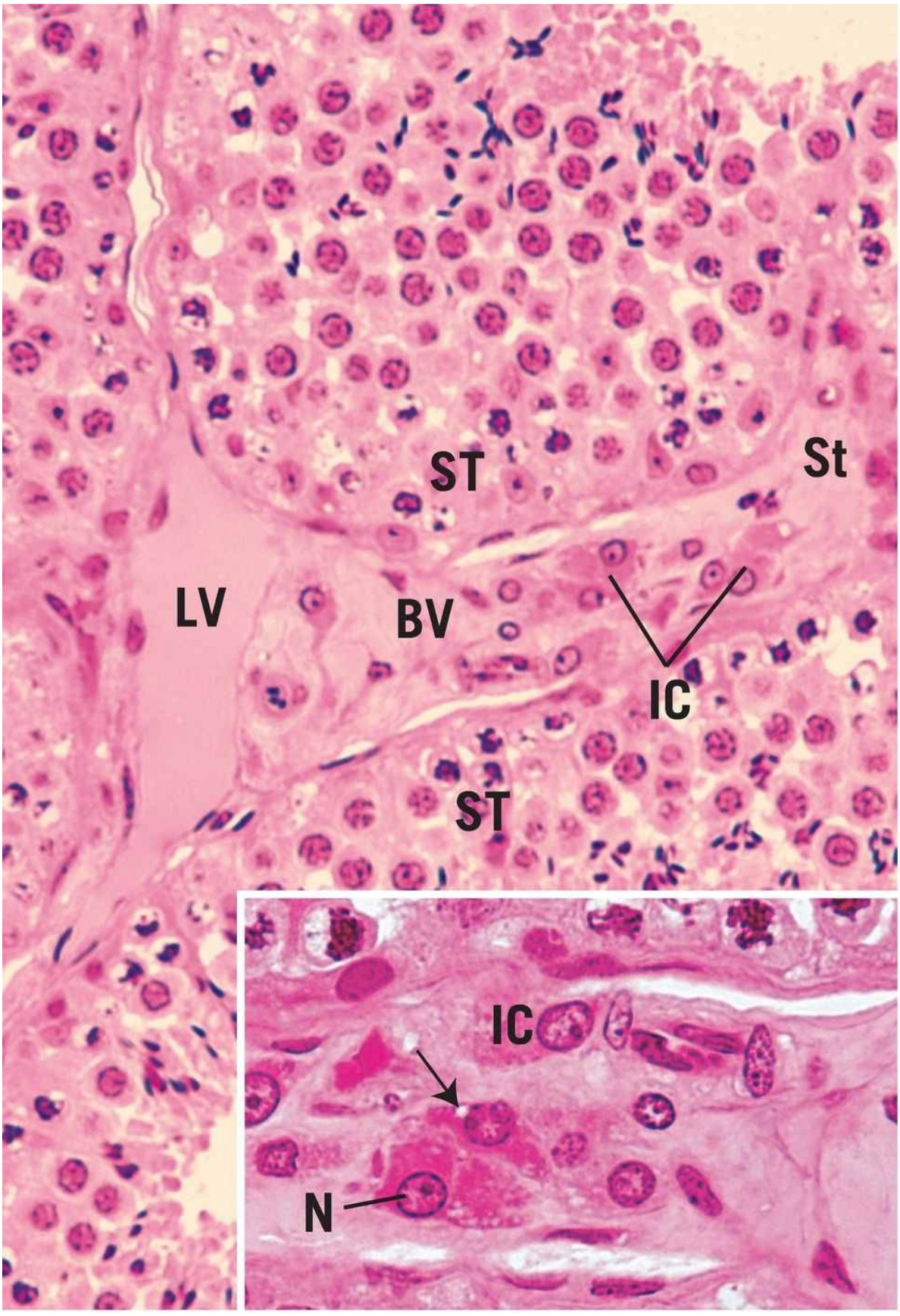
ST
St
LV
BV
IC
ST
IC
N

FIGURE 1

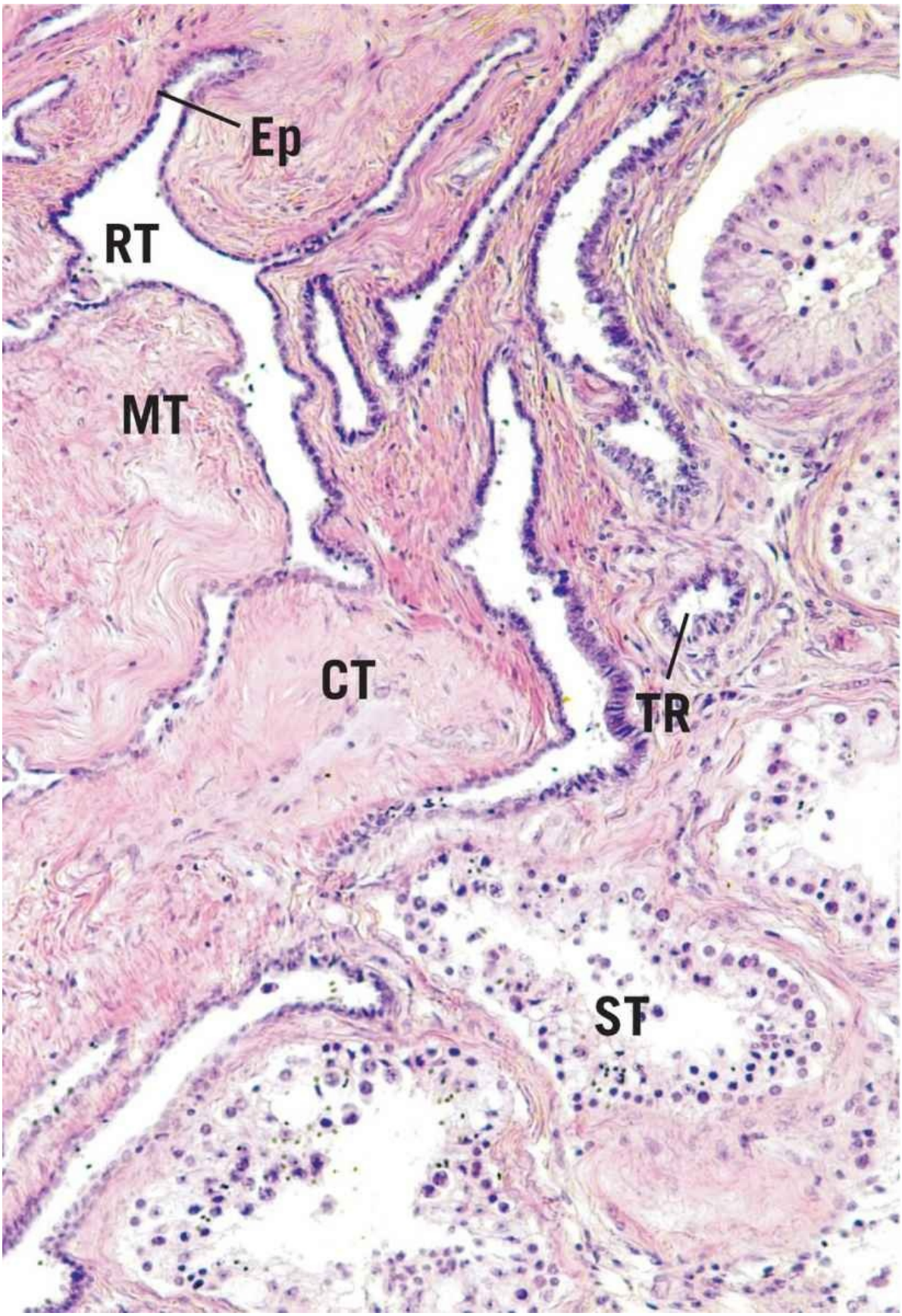
Ep
RT
MT
CT
TR
ST

FIGURE 2

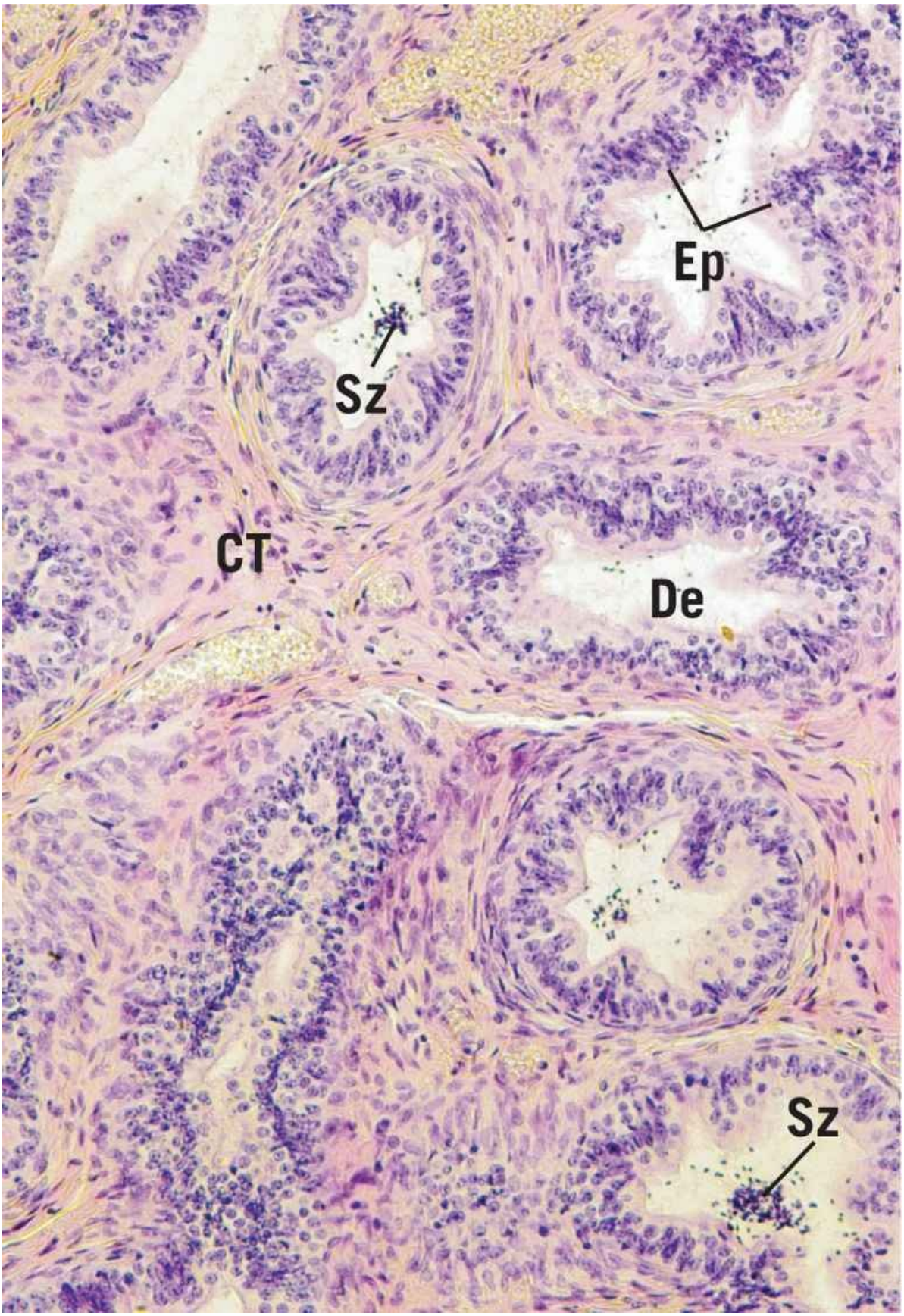
Ep
Sz
CT
De
Sz

FIGURE 3

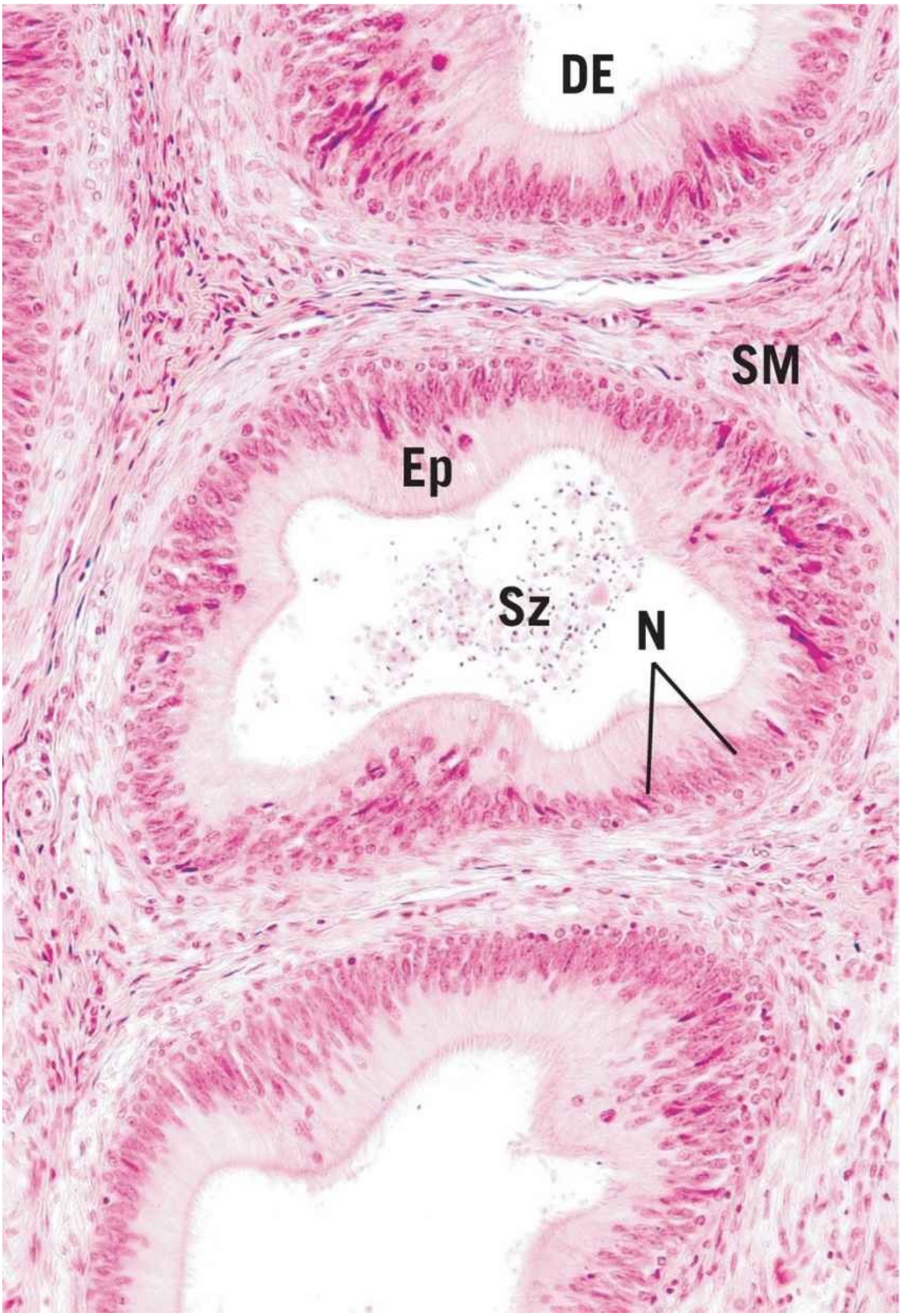
DE
SM
Ep
Sz
N

FIGURE 4

PLATE 18-3 Epididymis, Ductus Deferens, and Seminal Vesicle

FIGURE 1 Ductus epididymis. Monkey. Plastic section. ×270.

The pseudostratified stereociliated columnar **epithelium** (Ep) lining the lumen of the ductus epididymis is composed of two types of cells: short **basal cells** (BC), recognizable by their round nuclei, and tall columnar **principal cells** (PC), whose oval nuclei display one or more **nucleoli** (n). The **smooth muscle** (SM) cells, composing the wall of the epididymis, are circularly oriented and are surrounded by **connective tissue** (CT) elements. *Inset*. **Ductus epididymis. Monkey. Plastic section.** ×540. Observe the round nuclei of the **basal cells** (BC) and oval nuclei of the **principal cells** (PC). Clumped stereocilia (*arrows*) extend into the **spermatozoa** (Sz)-filled lumen.

FIGURE 2 Ductus deferens. Monkey. Plastic section. ×132.

The ductus deferens is a thick-walled, muscular tube that conveys spermatozoa from the ductus epididymis to the ejaculatory duct. The thick, muscular coat is composed of three layers of smooth muscle: **outer longitudinal** (OL), **middle circular** (MC), and **inner longitudinal** (IL). The fibroelastic **lamina propria** (LP) receives its **vascular supply** (BV) from vessels (*arrow*) that penetrate the three muscle layers. A pseudostratified columnar **epithelium** (Ep) lines the spermatozoa-filled **lumen** (L). *Inset*. **Ductus deferens. Monkey. Plastic section.** ×270. A higher magnification of the pseudostratified columnar **epithelium** (Ep) displays the presence of **stereocilia** (Sc).

FIGURE 3 Seminal vesicle. Human. Paraffin section. ×132.

The paired seminal vesicles are elongated tubular glands whose ducts join the ductus deferens just prior to the beginning of the ejaculatory ducts. The highly folded **mucous membrane** (MM) of the seminal vesicle is composed of

pseudostratified **epithelium** (Ep) with a thin **connective tissue core** (CT). The folded membrane anastomoses with itself, partitioning off small spaces (*asterisks*) that, although continuous with the central lumen, appear to be discrete regions. A region similar to the *boxed area* is presented at a higher magnification in Figure 4.

FIGURE 4 Seminal vesicle. Monkey. Plastic section. ×540.

This photomicrograph is a higher magnification of a region similar to the *boxed area* of the previous figure. Note that the tall **columnar cells** (CC) have basally located, round **nuclei** (N) and that their cytoplasm displays secretory granules (*arrows*). Short **basal cells** (BC) are occasionally present, which may function as regenerative cells for the epithelium. The secretory product is released into the **lumen** (L) as a thick fluid that coagulates in histological sections. Observe the presence of numerous **capillaries** (C) in the connective tissue core deep to the epithelium. Although **spermatozoa** (Sz) are frequently noted in the lumen of the seminal vesicles, they are not stored in this structure.

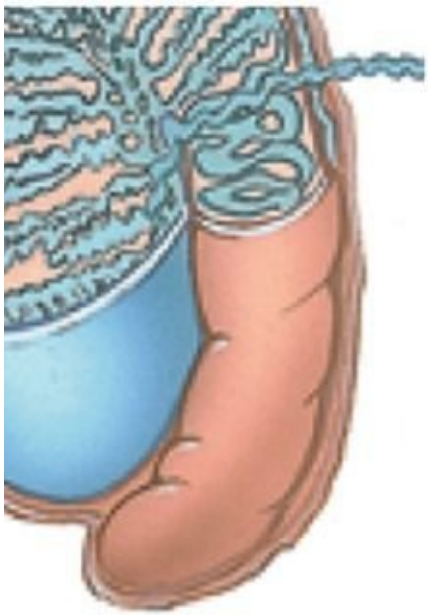

Epididymis

KEY

BC	basal cell	**LP**	lamina propria	**Sc**	stereocilia
BV	blood vessel	**MC**	middle circular muscle layer	**SM**	smooth muscle
C	capillaries			**Sz**	spermatozoa
CC	columnar cell	**MM**	mucous membrane		
CT	connective tissue	**N**	nucleus		
Ep	epithelium	**n**	nucleoli		
IL	inner longitudinal muscle layer	**OL**	outer longitudinal muscle layer		
L	lumen	**PC**	principal cell		

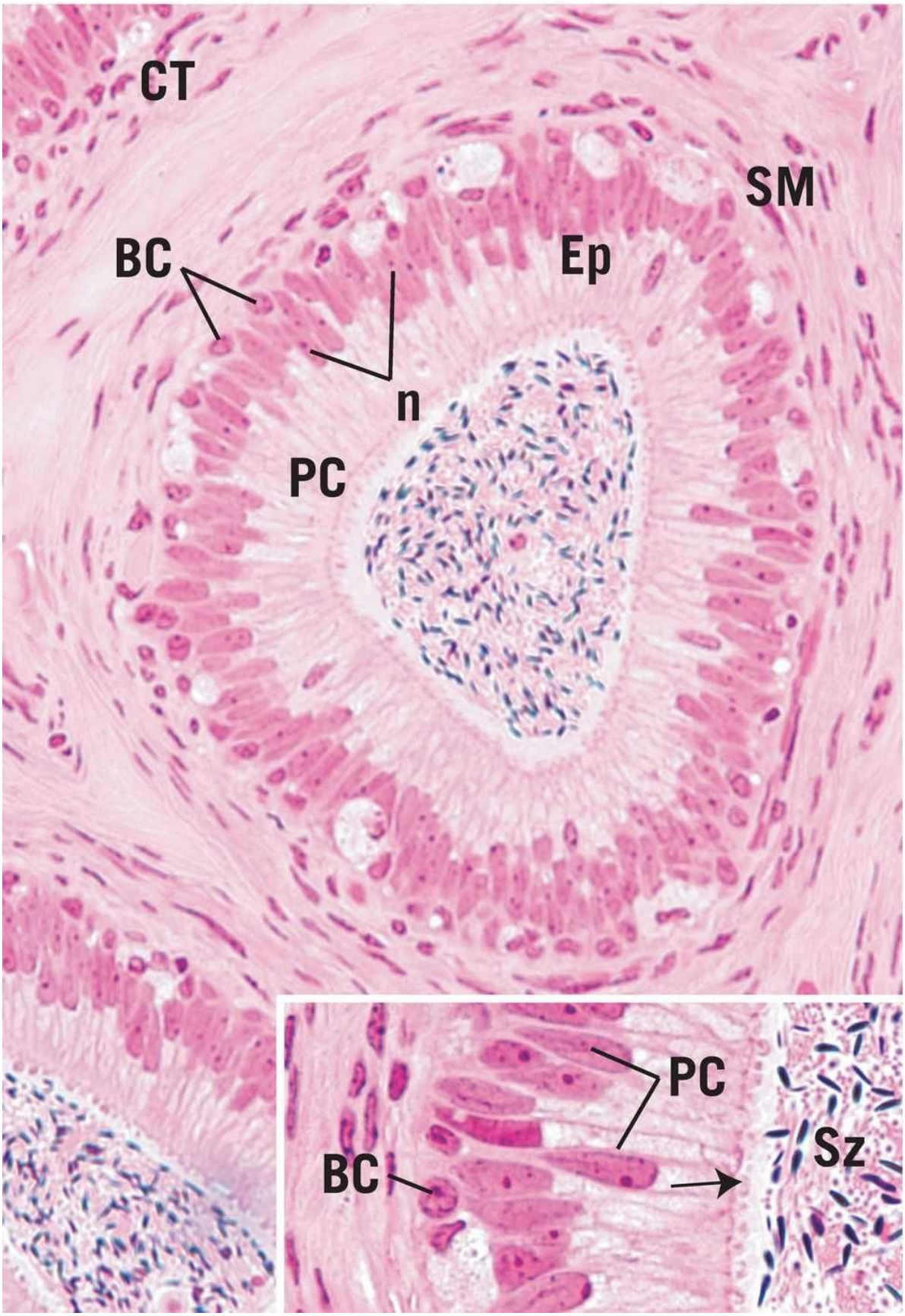
CT
SM
BC
Ep
n
PC
PC
BC
Sz

FIGURE 1

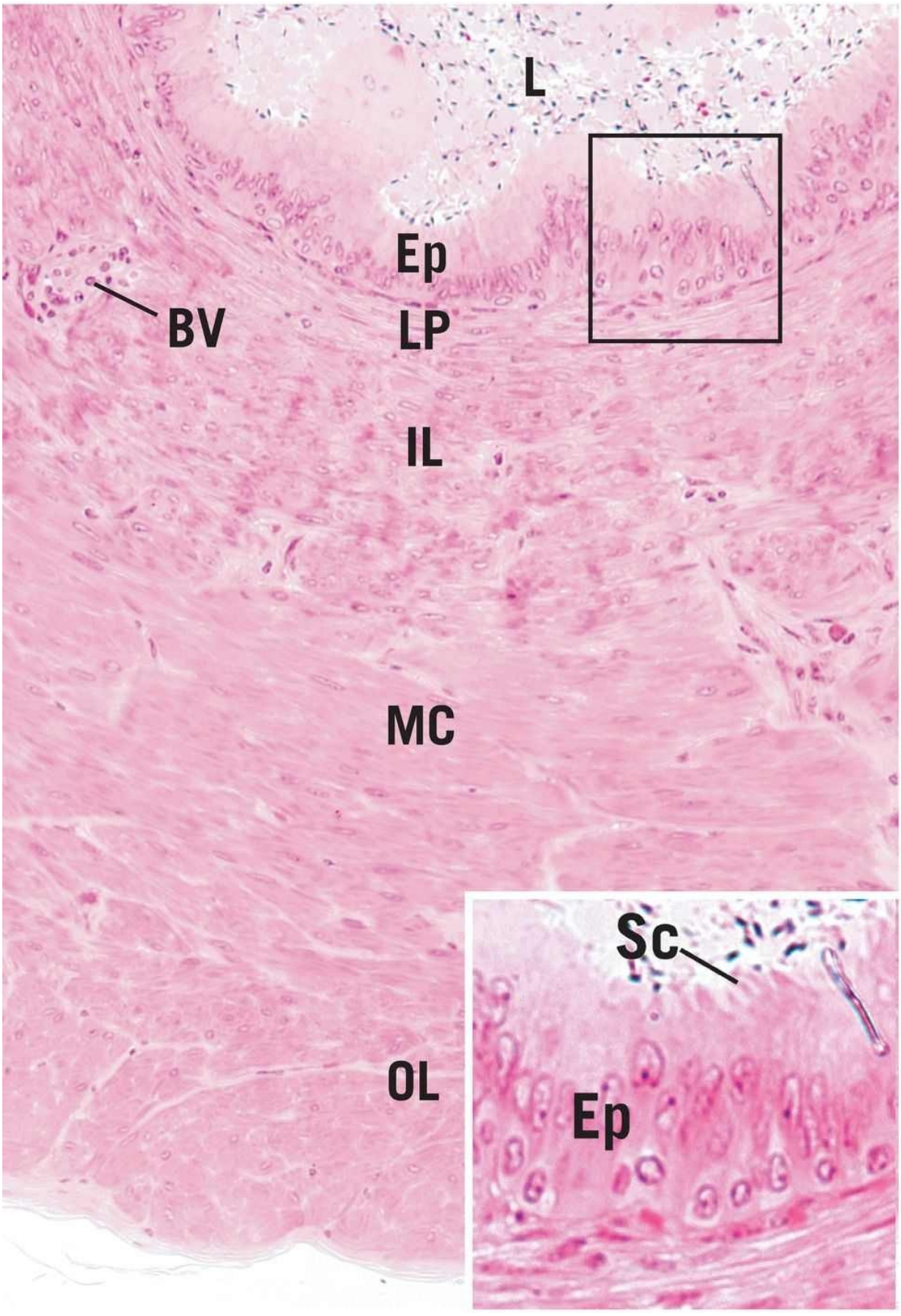
L
Ep
BV
LP
IL
MC
OL
Sc
Ep

FIGURE 2

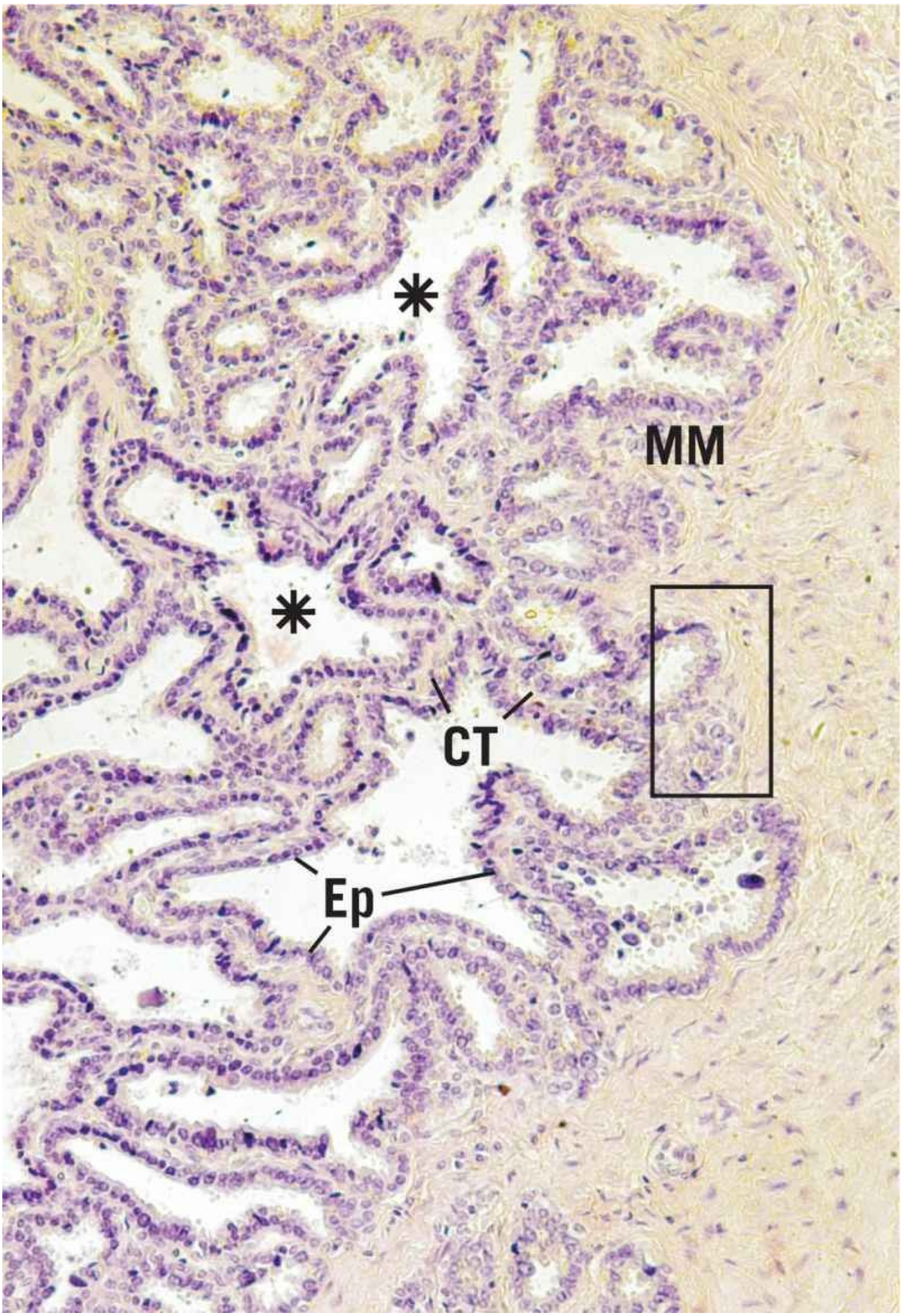
MM
CT
Ep

FIGURE 3

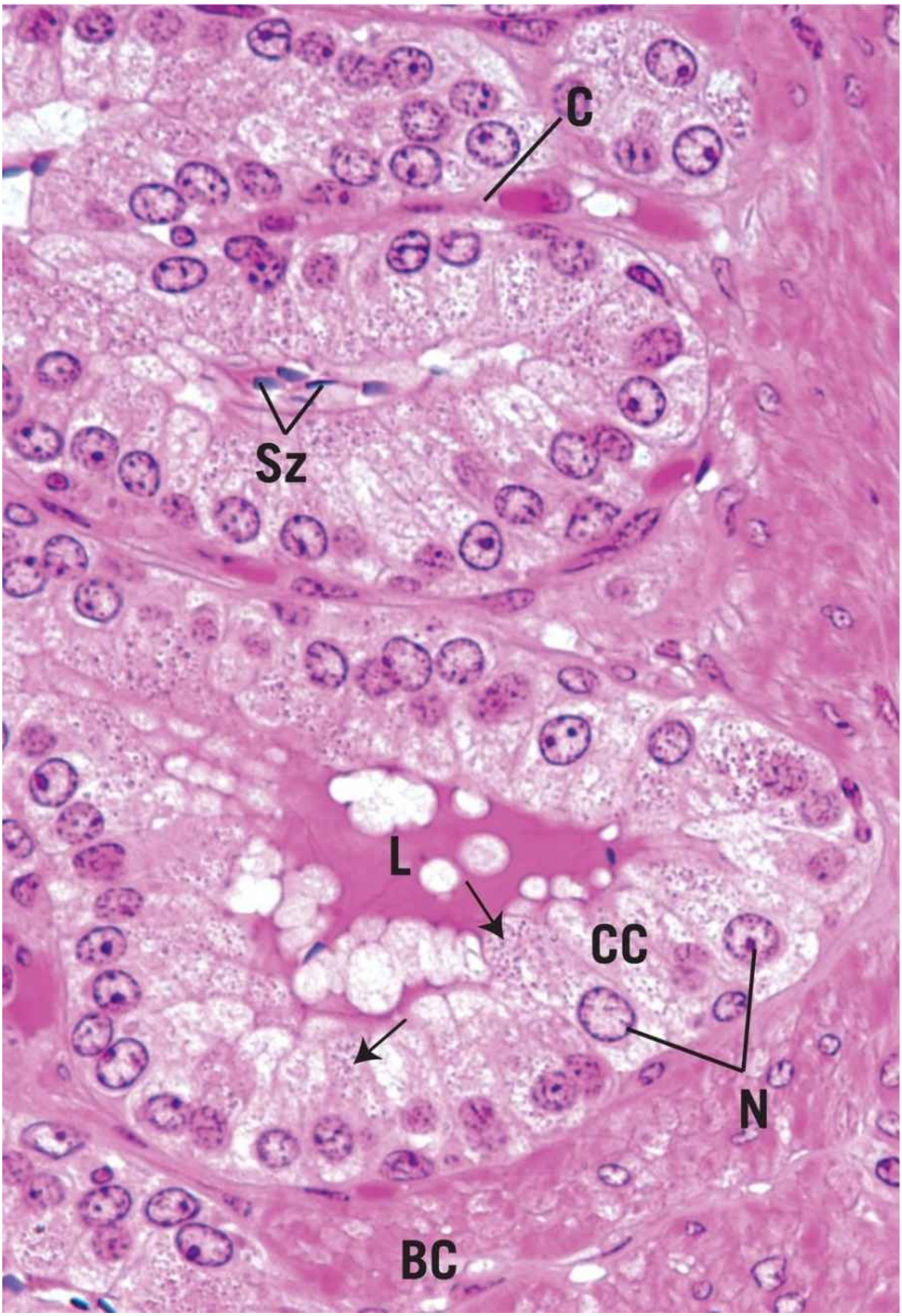
C
Sz
L
CC
N
BC

FIGURE 4

PLATE 18-4 Prostate, Penis, and Urethra

FIGURE 1 Prostate gland. Monkey. Plastic section. ×132.

The prostate gland, the largest of the male reproductive accessory glands, possesses a thick fibroelastic connective tissue capsule with which the connective tissue **stroma** (St) is continuous. Note that the stroma houses **smooth muscle** (SM) and blood vessels. The secretory portion of the prostate gland is composed of individual glands of varied shapes but consisting of a simple cuboidal-to-low columnar type of **epithelium** (Ep), although regions of pseudostratified columnar epithelia are readily apparent. A region similar to the *boxed area* is presented at a higher magnification in Figure 2.

FIGURE 2 Prostate gland. Monkey. Plastic section. ×540.

This photomicrograph is a higher magnification of a region similar to the *boxed area* of the previous figure. Observe that the fibroelastic connective tissue **stroma** (St) presents numerous **blood vessels** (BV) and **smooth muscle cells** (SM). The parenchyma of the gland is composed of **columnar cells** (CC) as well as short **basal cells** (BC). Note that the dome-shaped apices (*arrows*) of some of the columnar cells appear to protrude into the lumen, which contain a **prostatic concretion** (Pc). The number of these concretions, which may calcify, increases with age.

FIGURE 3 Penis. Human. x.s. Paraffin section. ×14.

The penis is composed of three erectile bodies: the two corpora cavernosa and the corpus spongiosum. The cross section of the **corpus spongiosum** (CS) displays the **urethra** (U), which is surrounded by **erectile tissue** (ET), whose irregular, endothelially lined **cavernous spaces** (Cs) contain blood. The spongy tissue is surrounded by the thick, fibrous **tunica albuginea** (TA). The three

cavernous bodies are surrounded by a looser connective tissue sheath to which the skin (removed here) is attached. The *boxed area* is presented at a higher magnification in Figure 4. *Inset*. **Penis. Human. x.s. Paraffin section.** ×14. The **cavernous spaces** (Cs) of the corpus cavernosum are larger than those of the corpus spongiosum. Moreover, the **fibrous trabeculae** (FT) are thinner, resulting in the corpora cavernosa becoming more turgid during erection than the corpus spongiosum.

FIGURE 4 Urethra. Human. Paraffin section. ×132.

This photomicrograph is a higher magnification of the *boxed area* of the previous figure. Note that the spongy **urethra** (U) is lined by a pseudostratified columnar **epithelium** (Ep) surrounded by a loose **connective tissue sheath** (CT), housing a rich **vascular supply** (BV). The entire urethra is enveloped by the **erectile tissue** (ET) of the corpus spongiosum. Additionally, the mucous **glands of Littré** (GL) deliver their secretory product into the lumen of the urethra, lubricating its epithelial lining.

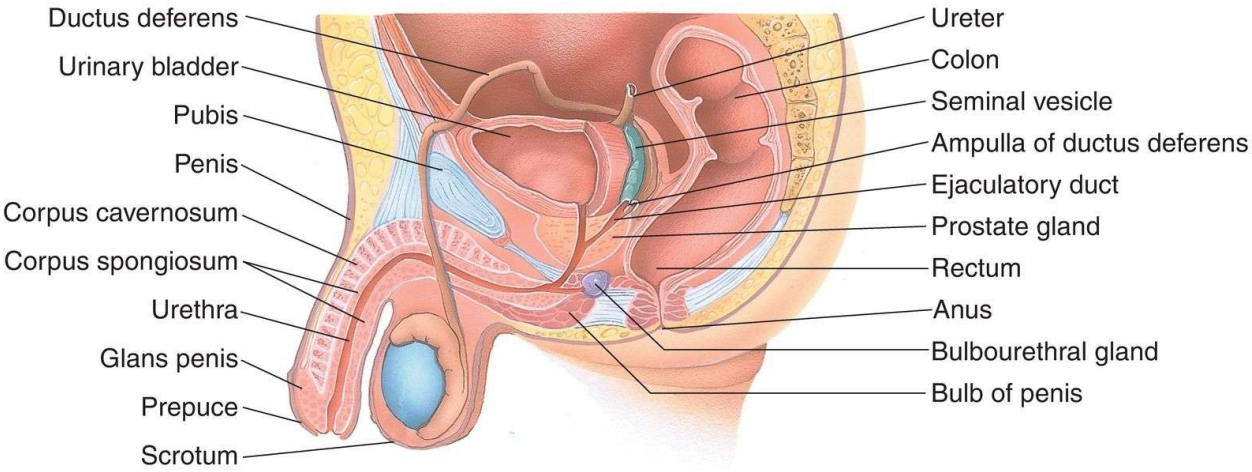

Male reproductive system

KEY

BC	basal cell	**CT**	connective tissue	**Pc**	prostatic concretion
BV	blood vessel	**Ep**	epithelium	**SM**	smooth muscle
CC	columnar cell	**ET**	erectile tissue	**St**	stroma
CS	corpus spongiosum	**FT**	fibrous trabeculae	**TA**	tunica albuginea
Cs	cavernous space	**GL**	glands of Littré	**U**	urethra

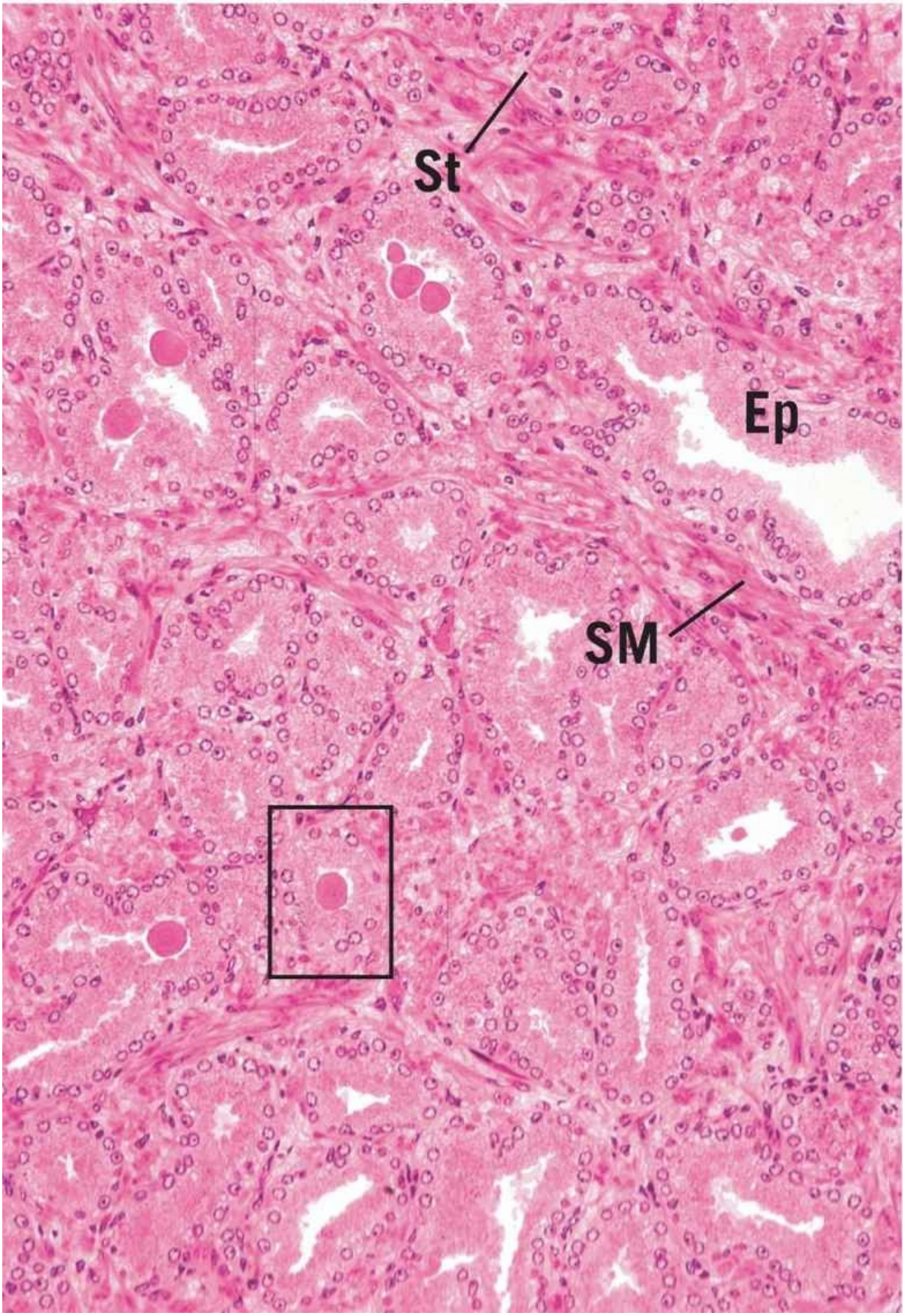
St
Ep
SM

FIGURE 1

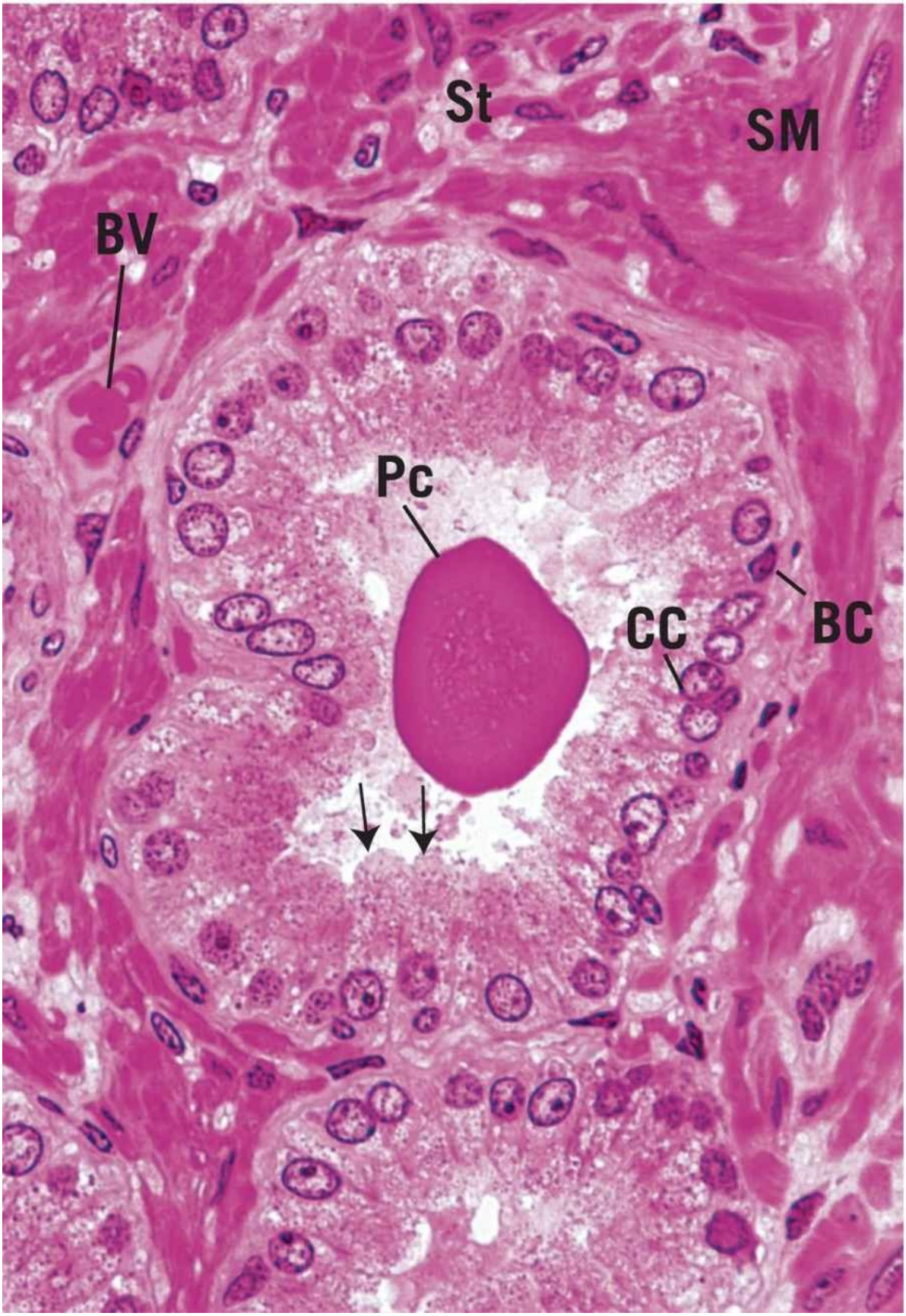
St
SM
BV
Pc
CC
BC

FIGURE 2

Cs
FT

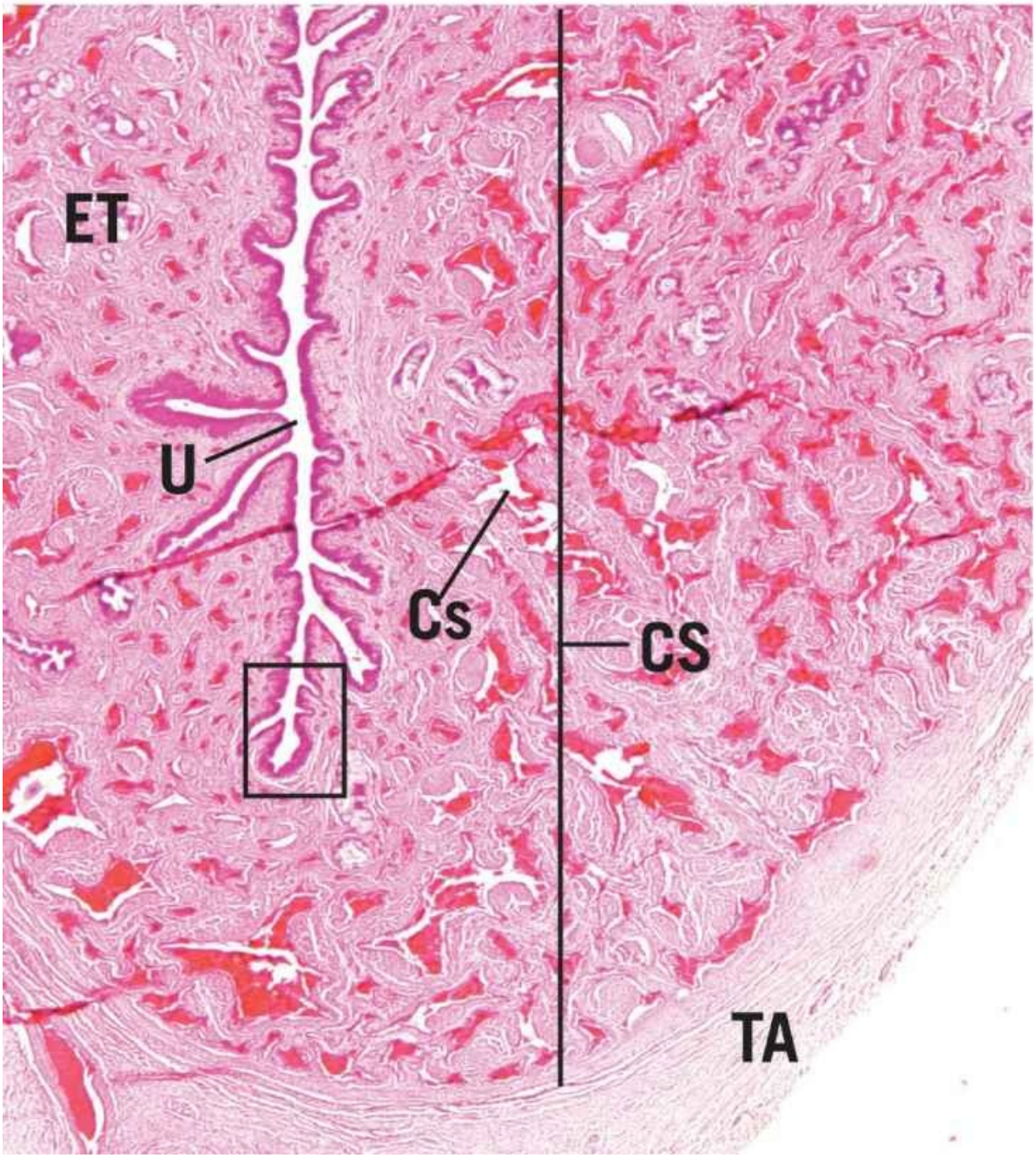
ET
U
Cs
CS
TA

FIGURE 3

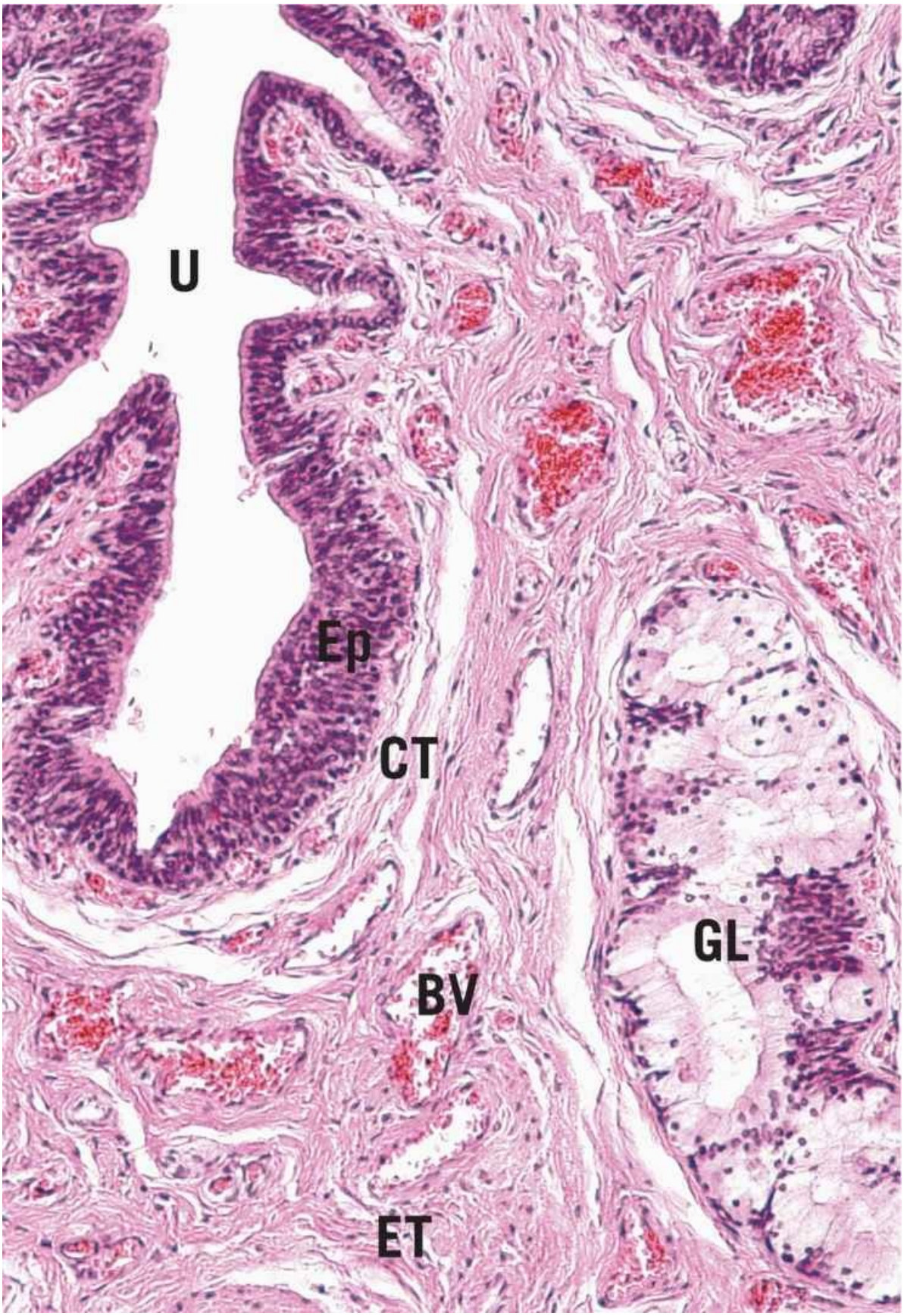
U
Ep
CT
GL
BV
ET

FIGURE 4

PLATE 18-5 Epididymis, Electron Microscopy

FIGURE 1 Epididymis. Rabbit. Electron microscopy. ×7,200.

The epithelial lining of the rabbit ductuli efferentes is composed of two types of tall columnar cells: **principal cells** (PC) and **ciliated cells** (CC). Note that both cell types possess numerous organelles, such as **Golgi** (G), **mitochondria** (m), and rough endoplasmic reticulum (*arrows*). Additionally, principal cells contain **dense bodies** (DB), probably a secretory material. (Courtesy of Dr. R. Jones.)

KEY

CC	ciliated cell	**G**	Golgi apparatus	**PC**	principal cell
DB	dense bodies	**m**	mitochondrion		

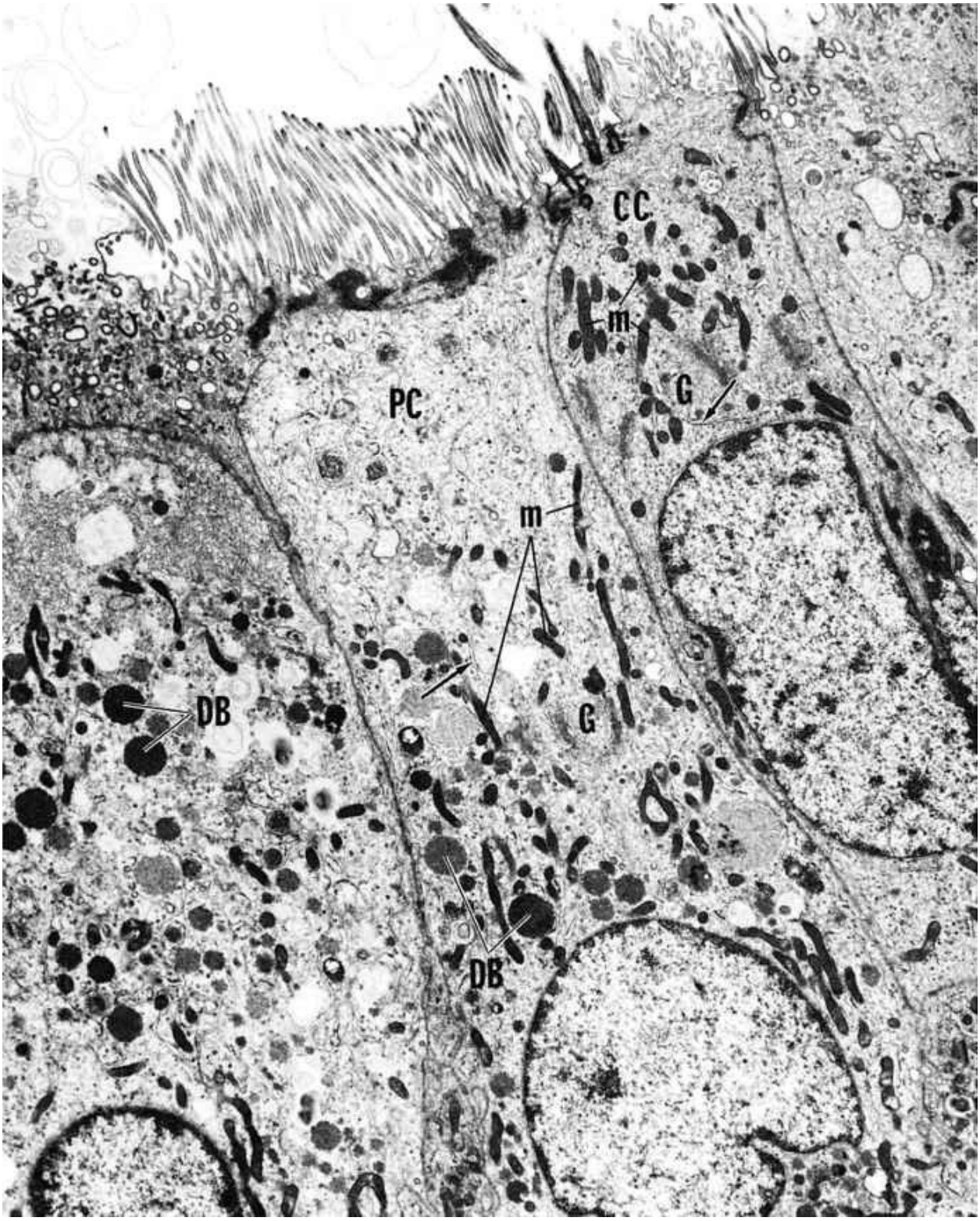

FIGURE 1

Selected Review of Histologic Images

REVIEW PLATE 18-1

FIGURE 1 Testis. Human. Paraffin section. ×56.

The testis has a connective tissue **capsule** (Ca), known as the tunica albuginea, which gives rise to slender **septa** (Se). Profiles of the highly convoluted **seminiferous tubules** (ST) are shown to be tightly packed.

FIGURE 2 Testis. Human. Paraffin section. ×132.

This is a higher magnification of an area similar to that depicted in the previous figure. Note that the profiles of the **seminiferous tubules** (ST) are pressed against each other (*arrowheads*) so that the connective tissue **septa** (Se) appear to be quite slender. The seminiferous tubules are lined by **seminiferous epithelium** (SE) responsible for spermatogenesis.

FIGURE 3 Testis. Human. Paraffin section. ×270.

The profile of the seminiferous tubule depicted in this photomicrograph displays **fibroblasts** (F) that populate the connective tissue wall of the seminiferous tubule. Observe that some of the cell types of the seminiferous epithelium are labeled, namely, **Sertoli cells** (SC), **primary spermatocytes** (1), and **spermatids** (Sp).

FIGURE 4 Testis. Human. Paraffin section. ×540.

This high-magnification photomicrograph of a smaller profile of a seminiferous tubule approximates the **basal compartment** (BC) and the **adluminal compartment** (AC) created by the tight junctions formed by **Sertoli cells** (SC). **Spermatogonia B** (B) and **primary spermatocytes** (1) are labeled.

KEY

1	primary spermatocyte	**BC**	basal compartment	**Se**	septa
AC	adluminal compartment	**Ca**	capsule	**SE**	seminiferous epithelium
		F	fibroblast	**Sp**	spermatid
B	spermatogonia B	**SC**	Sertoli cell	**ST**	seminiferous tubule

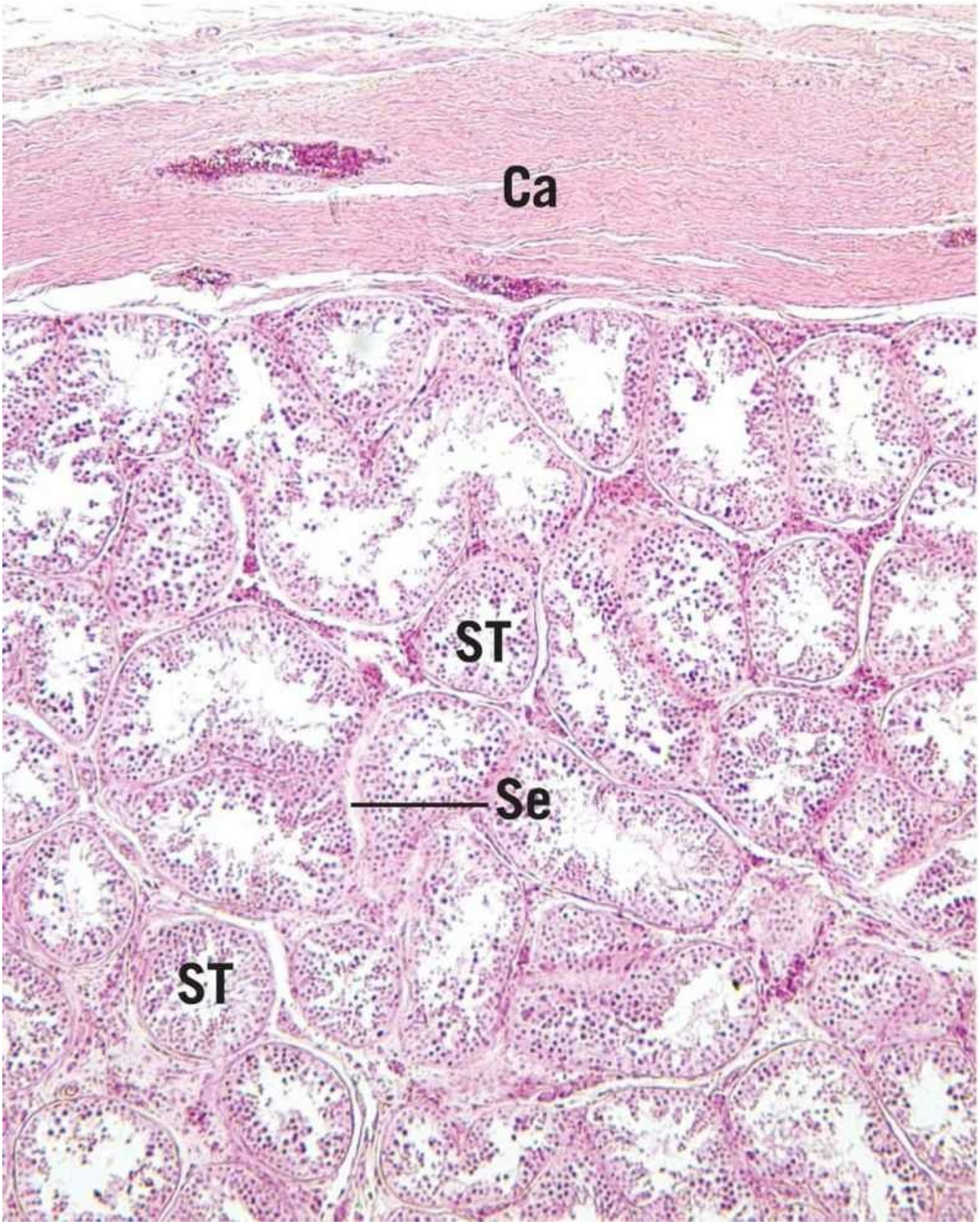

FIGURE 1

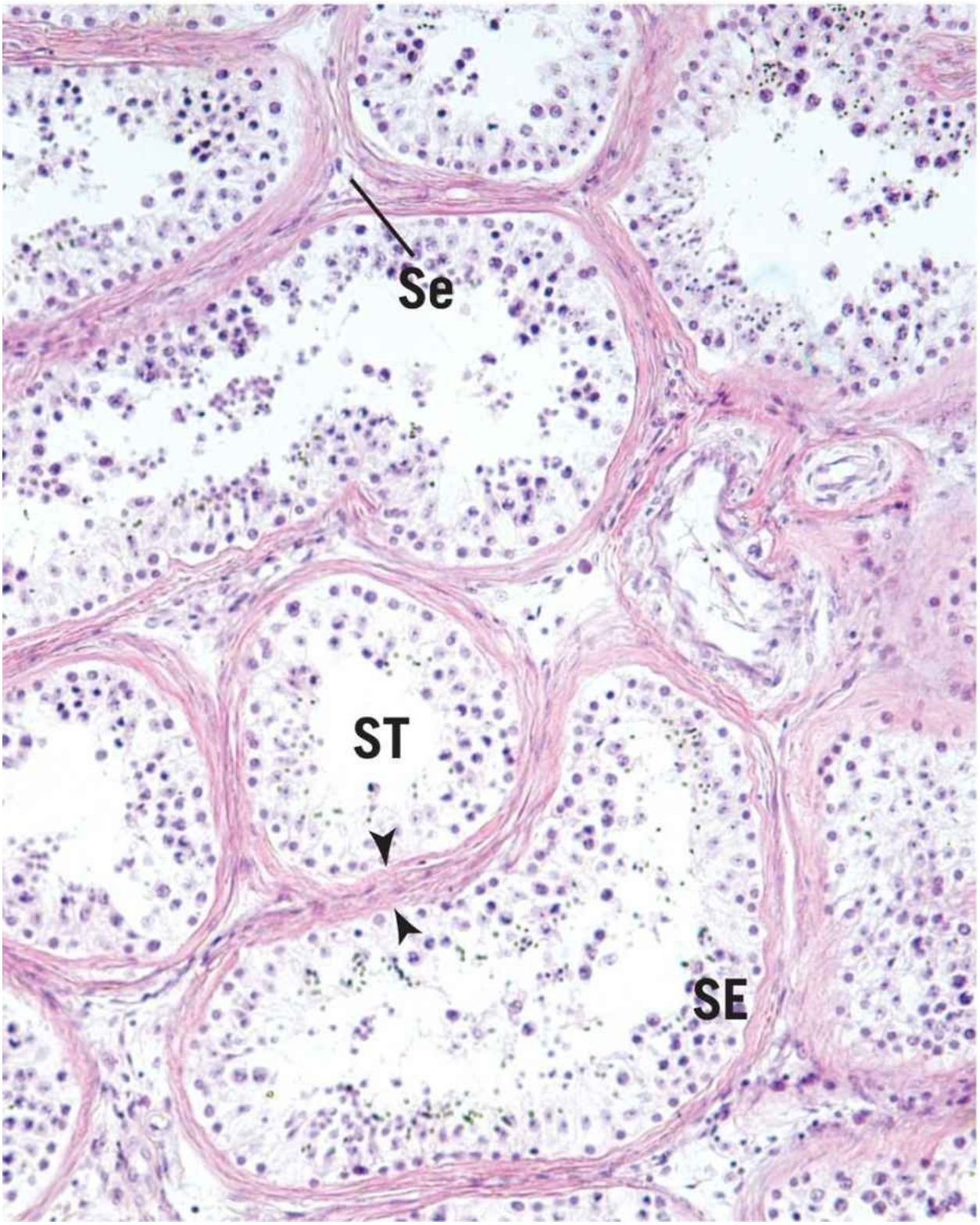

FIGURE 2

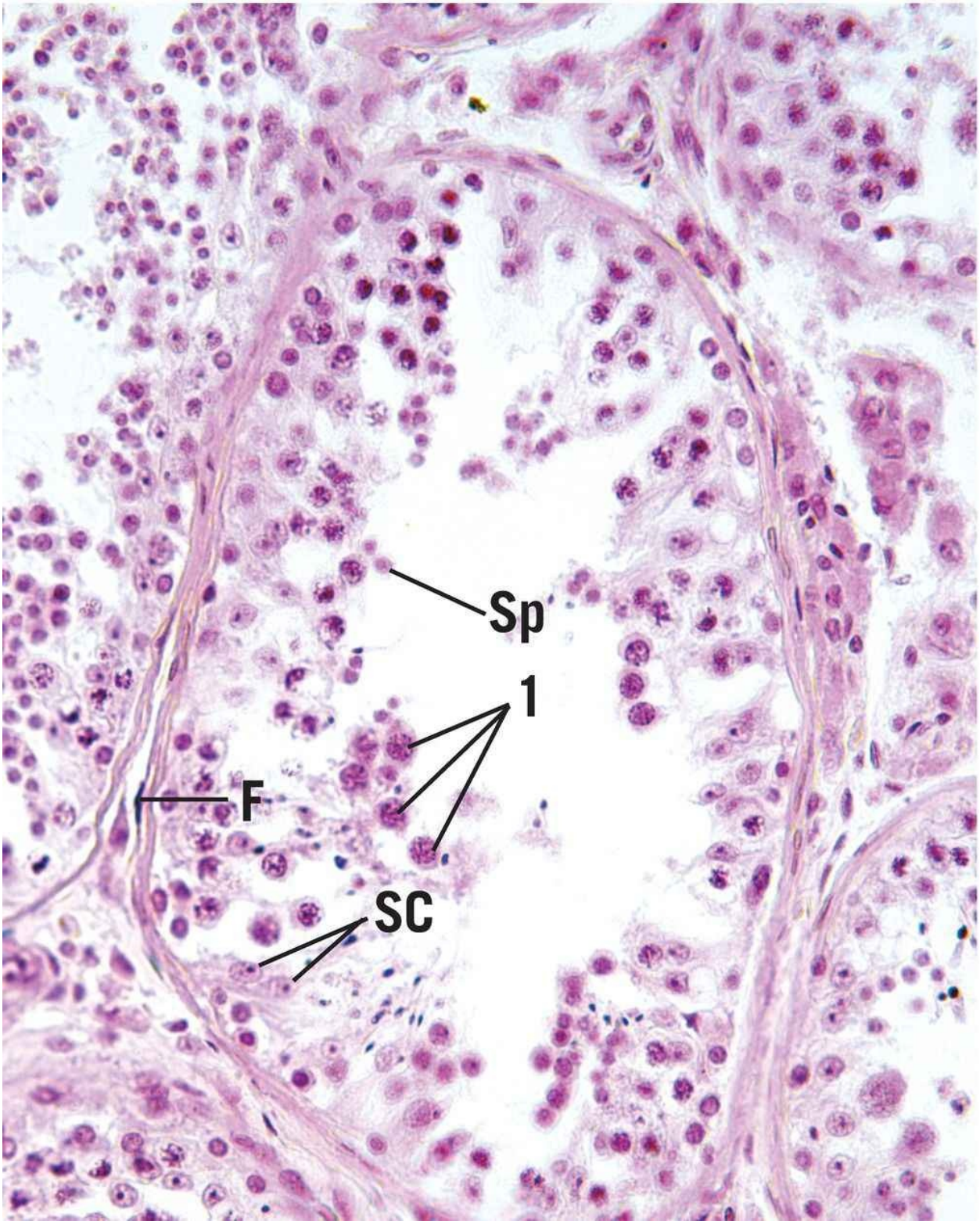

FIGURE 3

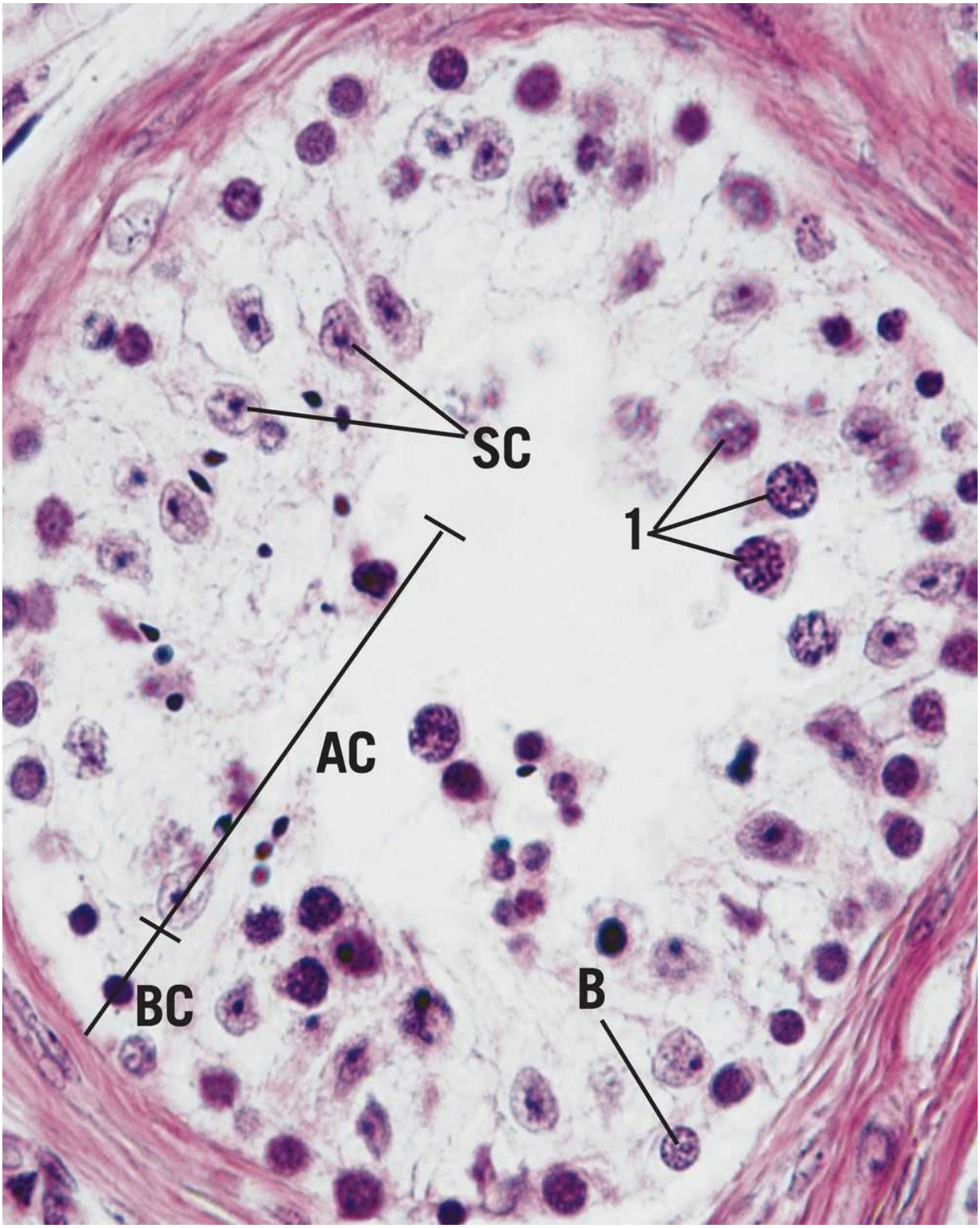

FIGURE 4

REVIEW PLATE 18-2

FIGURE 1 Prostate gland young. Human. Paraffin section. ×132.

The prostate gland of a young man displays its fibroelastic connective tissue **stroma** (St), which also has **smooth muscle** (SM) fibers scattered throughout. The **epithelium** (Ep) of the gland is simple columnar to stratified columnar and surrounds its **lumen** (L).

FIGURE 2 Prostate gland old. Human. Paraffin section. ×132.

The prostate gland of an older individual displays the accumulation of **prostatic concretions** (Pc) in its **lumen** (L). Otherwise, the **epithelium** (Ep) and the **stroma** (St) of the gland resemble that of a younger individual.

FIGURE 3 Seminal vesicle. Human. Paraffin section. ×132.

The tubular-shaped seminal vesicles have a highly convoluted **mucous membrane** (MM) that anastomoses with itself and forms **enclosed regions** (*asterisk*) of the **lumen** (L). The **pseudostratified columnar epithelium** (E) overlies a slender **connective tissue** (CT) core.

FIGURE 4 Ductus deferens. Human. Paraffin section. ×270.

The ductus deferens, also known as the vas deferens, is a very muscular tube that conducts spermatozoa from the epididymis to the ejaculatory duct. The **lumen** (L) contains, in addition to **spermatozoa** (Sp), cell remnants shed by the spermatids and not phagocytosed by Sertoli cells along the way. The **pseudostratified epithelium** (E) lining the lumen has **stereocilia** (Sc) and is separated from the fibroelastic **lamina propria** (LP) by a basement membrane. The thick muscular coat is composed of three layers of smooth muscle cells: **inner longitudinal** (IL), middle circular, and an outer longitudinal. Only the

inner longitudinal layer is shown in this photomicrograph.

KEY

CT	connective tissue	**L**	lumen	**SM**	smooth muscle
E	pseudostratified columnar epithelium	**LP**	lamina propria	**Sp**	spermatozoa
		MM	mucous membrane	**St**	stroma
Ep	epithelium	**Pc**	prostatic concretion		
IL	inner longitudinal layer	**Sc**	stereocilia		

FIGURE 1

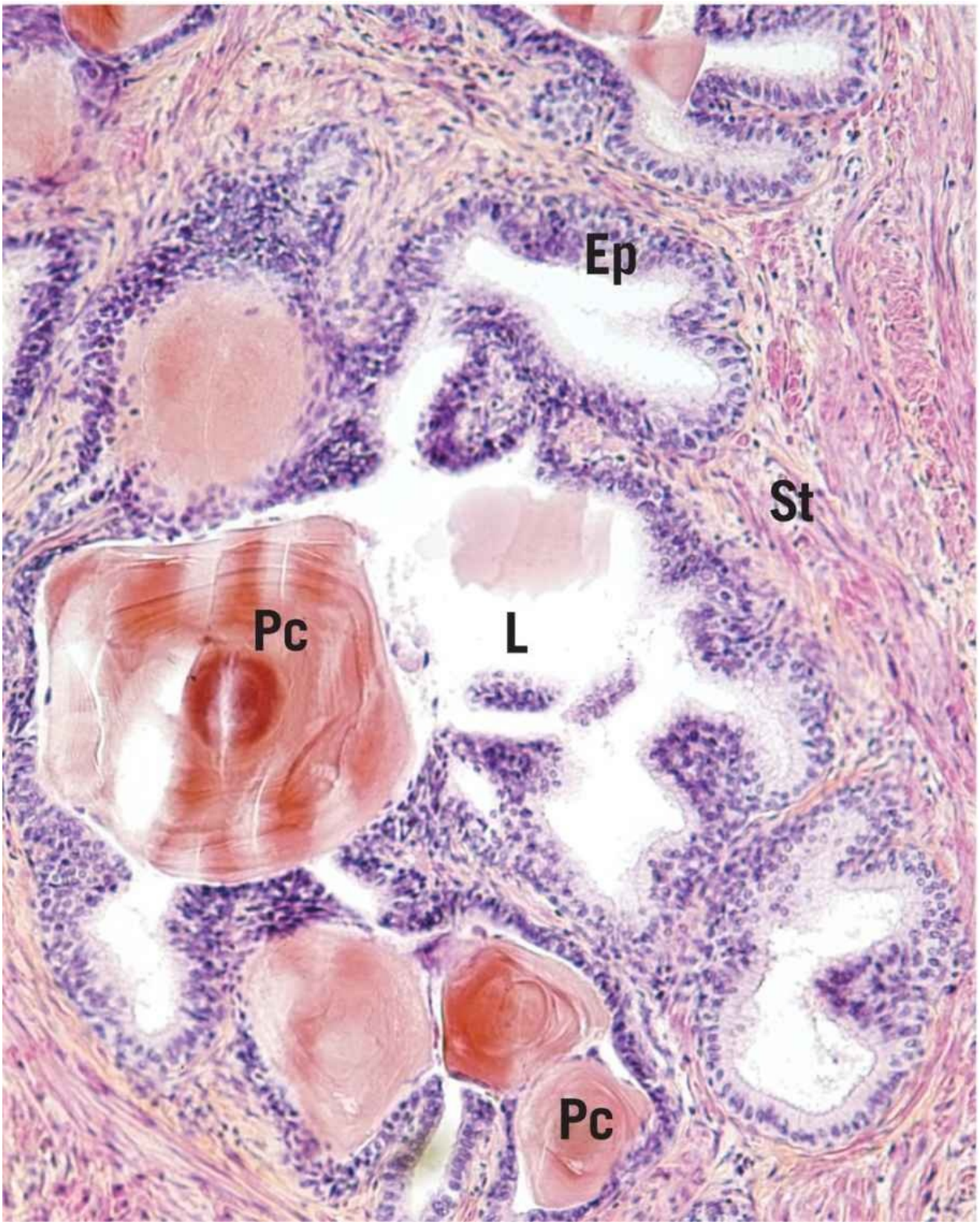

FIGURE 2

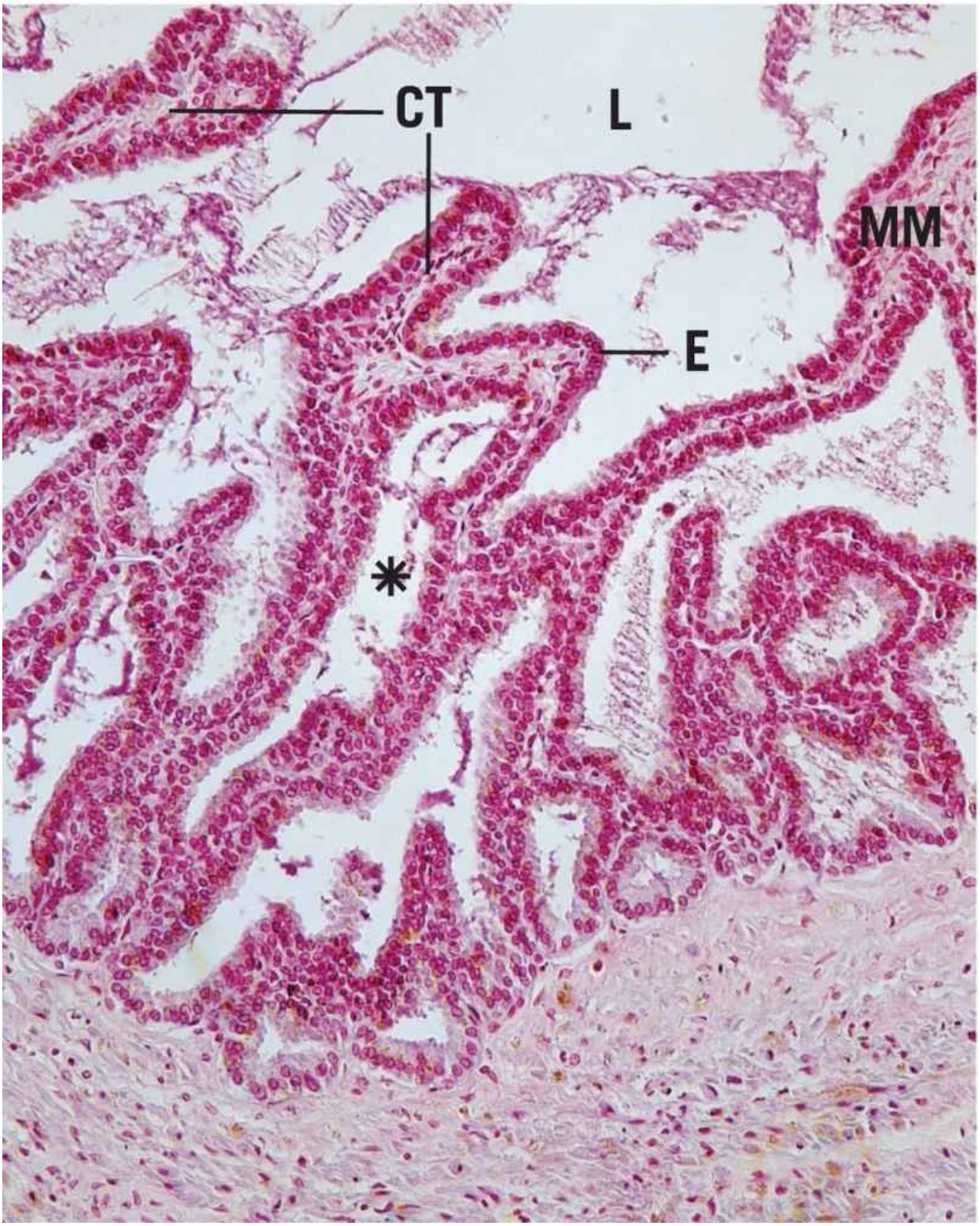

FIGURE 3

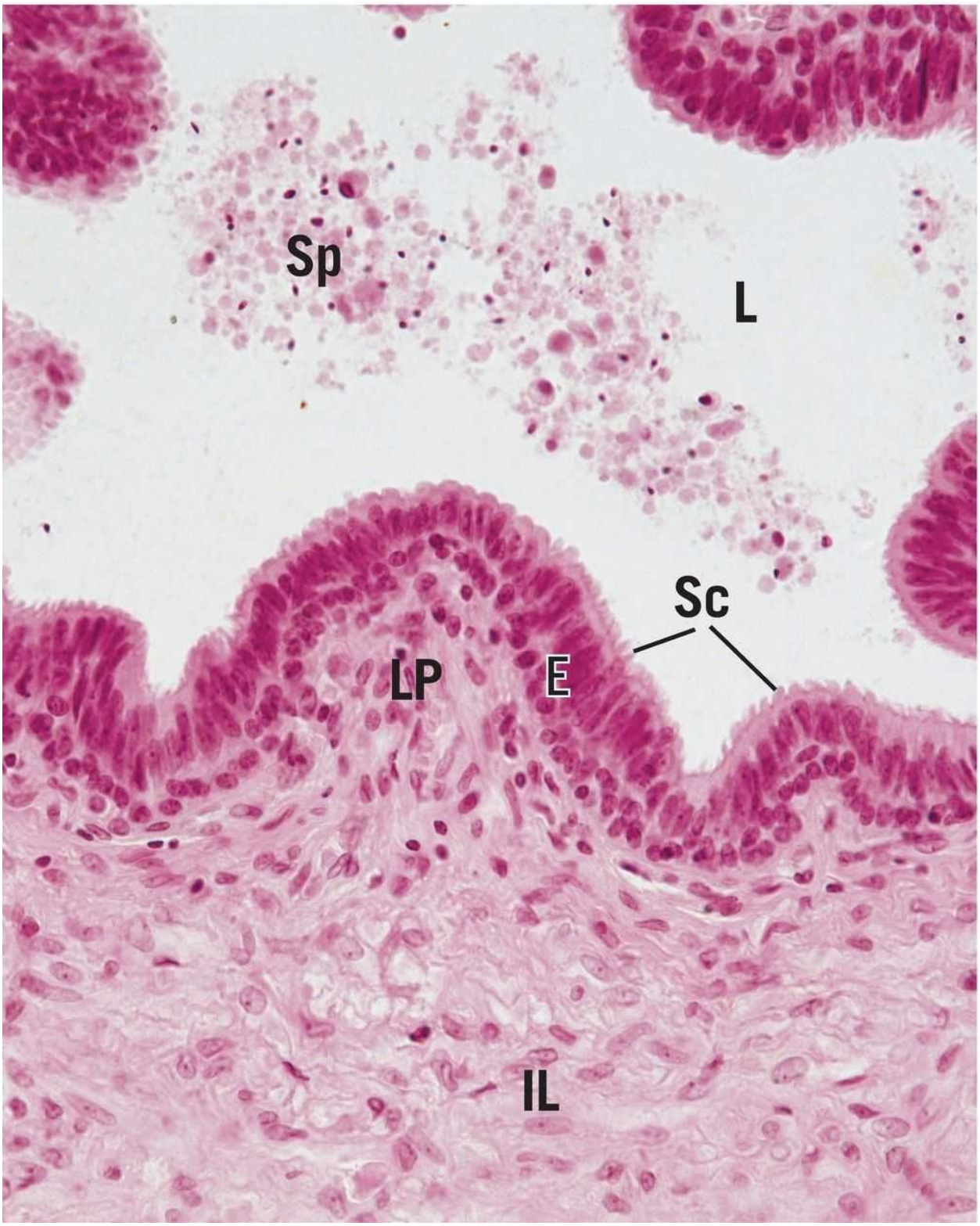

FIGURE 4

Summary of Histological Organization

I. TESTES

A. Capsule

The fibromuscular connective tissue **capsule** of the testes is known as the **tunica albuginea**, whose inner vascular layer is the **tunica vasculosa**. The capsule is thickened at the **mediastinum testis** from which **septa** emanate, subdividing the testis into approximately 250 incomplete **lobuli testis**, with each containing one to four **seminiferous tubules** embedded in a connective tissue **stroma**.

B. Seminiferous Tubules

Each highly convoluted **seminiferous tubule** is composed of a fibromuscular **tunica propria**, which is separated from the **seminiferous epithelium** by a **basement membrane**.

1. Seminiferous Epithelium

The **seminiferous epithelium** is composed of sustentacular **Sertoli cells** and a stratified layer of developing **male gametes**. Sertoli cells establish a blood-testis barrier by forming occluding junctions with each other, thus subdividing the seminiferous tubule into **adluminal** and **basal compartments**. The basal compartment houses **spermatogonia A** (both **light** and **dark**), **spermatogonia B**, and the basal aspects of Sertoli cells. The adluminal compartment contains the apical portions of Sertoli cells, **primary spermatocytes**, **secondary spermatocytes**, **spermatids**, and **spermatozoa**.

2. Tunica Propria

The **tunica propria** consists of loose collagenous connective tissue, **fibroblasts**, and **myoid cells**.

C. Stroma

The loose vascular connective tissue **stroma** surrounding seminiferous tubules houses small clusters of large, vacuolated-appearing endocrine cells, the **interstitial cells** (of Leydig).

II. GENITAL DUCTS

A. Tubuli Recti

Short, straight tubes, the **tubuli recti**, lined by **Sertoli-like cells** initially and **simple cuboidal epithelium** later, connect the seminiferous tubules to the **rete testis**.

B. Rete Testis

The **rete testis** is composed of cuboidal cell–lined labyrinthine spaces within the **mediastinum testis**.

C. Epididymis

1. Ductuli Efferentes

The **ductuli efferentes** compose the **head of the epididymis**, whose lumina are lined by **simple columnar** (tall ciliated and low nonciliated) **epithelium**. The walls of the ductules consist of fibroelastic connective tissue and **smooth muscle cells**.

2. Ductus Epididymis

The **ductus epididymis** comprises the **body** and **tail** of the **epididymis**. Its lumen is lined by a **pseudostratified** type of **epithelium** composed of short **basal** and tall **principal cells** bearing **stereocilia** (long microvilli). The epithelium is separated by a **basement membrane** from the connective tissue wall that houses **smooth muscle cells**.

D. Ductus (Vas) Deferens

The enlarged continuation of the ductus epididymis, the **ductus deferens**, is a highly muscular structure. The **mucosal lining** of its small **lumen** is composed of **pseudostratified stereociliated epithelium** lying on a thin fibroelastic **lamina propria**. Its thick, muscular coat is composed of three layers of **smooth**

muscle: an **inner** and **outer longitudinal** and a **middle circular** layer. A loose, fibroelastic **adventitia** surrounds the outer longitudinal muscle layer.

III. ACCESSORY GLANDS

A. Seminal Vesicles

As the **seminal vesicles**, two highly convoluted tubular structures, join the ductus deferens, they form the paired **ejaculatory ducts**. The highly folded **mucous membrane** of the seminal vesicle is composed of a **pseudostratified epithelium**, whose columnar cells are interspersed with short **basal cells**, sitting on a fibroelastic **lamina propria**. The muscular coat is composed of **inner circular** and **outer longitudinal** layers of **smooth muscle** and is invested by a fibrous **adventitia**.

B. Prostate Gland

The ejaculatory ducts join the urethra as these three structures traverse the substance of the **prostate gland**, whose **capsule** is composed of fibroelastic connective tissue and **smooth muscle cells**. The dense **stroma** of the gland is continuous with the capsule. The **parenchyma** of the prostate is composed of numerous individual glands disposed in three layers: **mucosal**, **submucosal**, and **external (main)**. The **lumina** of these three groups drain into three systems of **ducts** that lead into the expanded **urethral sinus**. The folded mucosa of the glands is composed of **simple cuboidal** to **columnar** (with regions of pseudostratified columnar) **epithelia** supported by fibroelastic vascular **stroma** displaying **smooth muscle cells**. Frequently, the lumina of the glands of older men possess round-to-ovoid **prostatic concretions** that are often lamellated and may become calcified.

C. Bulbourethral Glands

Each small **bulbourethral (Cowper's) gland** possesses a thin connective tissue **capsule** whose septa subdivide the gland into **lobules**. The **cuboidal-to-columnar cells** lining the lumen of the gland possess flattened, basally located **nuclei**. The main **duct** of each gland delivers its mucous secretory product into the **cavernous (spongy) urethra**.

IV. PENIS

The **penis**, ensheathed in **skin**, possesses a thick, collagenous capsule, the **tunica albuginea**, that encloses the three cylindrical bodies of **erectile tissue**. The two dorsally positioned **corpora cavernosa** are incompletely separated from each other by **septa** derived from the tunica albuginea. The **corpus cavernosum urethrae (corpus spongiosum)** contains the spongy portion of the **urethra**. The vascular spaces of the erectile tissues are lined by **endothelium**.

V. URETHRA

The male **urethra** is subdivided into three regions: **prostatic**, **membranous**, and **spongy (penile)** urethra.

A. Epithelium

The **prostatic portion** is lined by **transitional epithelium**, whereas the **membranous** and **spongy portions** are lined by **pseudostratified-to-stratified columnar epithelium**. The **spongy urethra** frequently displays regions of **stratified squamous epithelium**. **Goblet cells** and **intraepithelial glands** are also present.

B. Lamina Propria

The **lamina propria** is composed of a type of **loose connective tissue** housing **elastic fibers** and **glands of Littré**. **Smooth muscle**, oriented longitudinally and circularly, is also evident.

CHAPTER 19

SPECIAL SENSES

CHAPTER OUTLINE

GRAPHICS

Graphic 19-1	Eye p. 540
Graphic 19-2	Ear p. 541

TABLES

Table 19.1	Specialized Receptors, Their Function and Location p. 533
Table 19.2	Layers of the Retina p. 534
Table 19.3	Cells of the Spiral Organ of Corti p. 538

PLATES

Plate 19-1	Eye, Cornea, Sclera, Iris, and Ciliary Body p. 542
Figure 1	Cornea
Figure 2	Sclera
Figure 3	Iris
Figure 4	Ciliary body
Plate 19-2	Retina, Light, and Scanning Electron Microscopy (SEM) p. 544
Figure 1	Tunics of the eye
Figure 2	Retina. Pars optica
Figure 3	Rods and cones (SEM)
Plate 19-3	Fovea, Lens, Eyelid, and Lacrimal Glands p. 546
Figure 1	Fovea centralis
Figure 2a	Lens
Figure 2b	Lens
Figure 3	Eyelid
Figure 4	Lacrimal gland
Plate 19-4	Inner Ear p. p. 548
Figure 1	Inner ear
Plate 19-5	Cochlea p. 550
Figure 1	Cochlea
Plate 19-6	Spiral Organ of Corti p. 552
Figure 1	Spiral organ of Corti
Review Plate 19-1 p. 554	
Figure 1	Retina. Monkey. Paraffin section
Figure 2	Retina. Monkey. Paraffin section
Figure 3	Eyelid. Human. Paraffin section
Figure 4	Eyelid. Human. Paraffin section

The organs of special senses include the gustatory, olfactory, touch, visual, auditory, and vestibular systems. The gustatory apparatus, consisting of taste buds, is discussed in Chapter 13, and the olfactory epithelium is treated in Chapter 12. The present chapter details sensory endings, the microscopic morphology of the eye, involved with visual sensations, and the ear, involved with auditory and vestibular sensations.

Sensory Endings

Sensory endings are located at the terminus of dendrites. These specialized receptors (see Table 19-1) are members of the general somatic or general visceral afferent pathways. Some are specialized to respond to stimuli, such as pressure, touch, temperature, as well as pain and itch, on the external surface of the body (**exteroceptors**); others are designed to collect sensory information from internal body organs monitoring the activity of these organs as components of the general visceral afferent pathways (**interoceptors**). Additionally specialized receptors are incorporated into muscles and tendons to perceive the localization of the body in three-dimensional space (**proprioceptors**).

Table 19-1 Specialized Receptors, Their Function and Location

Receptor	Type	Function and Location
Peritrichial nerve endings	Nonencapsulated	Are nonmyelinated and have no associated Schwann cells. Most are coupled with hair follicles and react to the hair's motion. The sensation is interpreted as touch or being tickled.
Merkel's disks	Nonencapsulated	Mechanoreceptors located in the stratum basale of the epidermis
Meissner's corpuscles	Encapsulated	Located in the dermal papillae of the dermis and respond to touch sensations
Pacinian corpuscles	Encapsulated	Resemble an onion since epitheloid cells form concentric layers around a naked nerve ending. These corpuscles, located in the hypodermis, mesocolon, and mesentery respond to vibration, pressure, and deep touch.
Ruffini's endings	Encapsulated	Are composed of highly branched nerve termini surrounded by fibroblast-like cells. They respond to pressure and stretch and are located in nail beds, periodontal ligament, dermis of the skin, and capsules of joints.
Krause's end bulbs	Encapsulated	These spherical capsules containing a naked nerve ending are located in the connective tissues just deep to the epithelium, capsules of joints, peritoneum, and in the dermis of skin. Their function is not known.
Muscle spindles	Encapsulated	Described in the chapter on Muscle. They respond to alteration in the length and rate of change in muscle and thus function in proprioception.
Golgi tendon organs	Encapsulated	Described in the chapter on Muscle. Respond to changes in the tension and the rate of tension change around a joint, thus function in proprioception.
Thermoreceptors	Nonencapsulated	They are assumed to be naked nerve endings located in the epidermis that respond to temperature. Their morphology is not known.
Nociceptors	Nonencapsulated	Branched naked nerve endings located in the epidermis. They are stimulated by extremes in temperature, by damage to the epidermis and underlying structures as well as to certain chemicals as pain sensation.

The special senses of sight, hearing, and balance involve the eyes and the various internal components of the ear.

Eye

The eye is a sensory organ whose lens focuses rays of light originating in the external environment onto photosensitive cells of the retina (see Graphic 19-1). The intensity, location, and wavelengths of the transmitted light are partially processed by the retina, and the information is transmitted for further processing and interpretation by the visual cortex of the brain as three-dimensional color images of the external milieu.

- Because the eyes are set apart and because their visual fields overlap, such three-dimensional imaging becomes possible.
- Each eyeball, protected by the eyelids, is movable by means of a group of **extrinsic skeletal muscles** that insert into its fibrous outer tunic, thus

assisting in suspending it in its bony orbit and directing the pupil to the most advantageous position for perceiving the image viewed. The anterior surface of the eye is bathed in **tears**, a complex mixture of proteins, the antibacterial enzyme **lysozyme**, salts, peptides, and organic molecules in a fluid medium secreted by the **lacrimal gland**.

Three coats constitute the wall of the eyeball: the outer fibrous tunic (corneoscleral layer), the middle vascular tunic (uvea), and the inner retinal tunic.

Corneoscleral Layer

The **fibrous tunic** (**corneoscleral layer**) is composed of the opaque, white **sclera** that covers the posterior aspect of the eyeball and the transparent **cornea** that covers the anterior one-sixth of the eye.

The junction between the sclera and the cornea is known as the **limbus**. It is at the limbus that a **trabecular meshwork** of the connective tissue stroma of the cornea is connected with the **canal of Schlemm** permitting aqueous humor to leave the anterior chamber of the eye and enter the venous network.

The cornea has a very rich sensory nerve supply consisting of free nerve endings and is composed of six layers: a stratified squamous nonkeratinized **corneal epithelium**; a thin fibrillar lamina, known as **Bowman's membrane**, composed mostly of type I collagen fibers; the **stroma**, a transparent, thick membrane composed of approximately 250 lamellae of type I collagen fibers that are parallel to each other within each lamella but not to those in the adjacent lamellae, associated with these lamellae are slender elastic fibers, glycosaminoglycans, and fibroblasts; the recently revealed **pre-Descemet layer** (**Dua layer**) composed of tough type I collagen fibers that provide strong support to the cornea; **Descemet's membrane**, a thick basement membrane that separates the innermost **corneal endothelium**, a simple squamous epithelium, from the stroma. The corneal endothelium maintains the cornea in a mildly dehydrated condition, which contributes to its transparency.

Vascular Tunic

The **vascular tunic** consists of several regions: the anteriorly positioned **iris** and **ciliary body** and the posteriorly located, highly vascular and pigmented **choroid**. **Melanocytes** located in the epithelium and stroma of the iris block light from passing through the iris, except at the pupil. Additionally, **eye color** is

related to the abundance of melanin produced by these melanocytes, in that a large amount of melanin imparts dark color to the eyes, whereas less melanin renders the eyes light in color.

Intrinsic smooth muscles represented by the **sphincter pupillae** and **dilatator pupillae muscles,** located in the iris, function to adjust the **pupil**, the aperture of the iris, whereas intrinsic ciliary smooth muscles located within the ciliary body function to release tension on the lens, thus permitting near focus (accommodation) by altering the thickness of the lens.

Retinal Tunic

The innermost **retinal tunic** is composed of 10 layers responsible for photoreception and impulse generation (see Table 19-2). The two photoreceptors are the **rhodopsin-synthesizing rods** and **iodopsin-forming cones**, with the former sensitive to dim and the latter sensitive to bright light. Axons of connecting neurons, located within the retina, leave the eye via the **optic nerve** to synapse in the brain. The two deepest layers, the retinal pigment epithelium and the layer of rods and cones, bear the major responsibility for photoreception.

Table 19-2 Layers of the Retina

Layer	Description
Pigment epithelium	Synthesizes melanin that absorbs light that activates rods and cones, phagocytoses the shed tips of rods and cones, and esterifies vitamin A
Layer of rods and cones	Photosensitivity; rods are sensitive to low light intensity, and cones are sensitive to bright light and perceive color
External limiting membrane	Zonulae adherentes formed between the photoreceptor cells and Müller cells (therefore, it is not a membrane)
Outer nuclear layer	Houses the nuclear regions of rods and cones
Outer plexiform layer	Region of synapse between axons, photoreceptor cells, and dendrites of horizontal and bipolar cells
Inner nuclear layer	Houses the nuclear regions of Müller, bipolar, amacrine, and horizontal cells
Inner plexiform layer	Region where synapses occur among axons and dendrites of amacrine, bipolar, and ganglion cells
Ganglion cell layer	Region of the cell bodies of multipolar neurons as well as of neuroglial cells
Optic nerve fiber layer	Region where the unmyelinated axons of ganglion cells join to form the optic nerve. Once the fibers pierce the sclera, they become myelinated
Inner limiting membrane	Composed of the expanded terminal processes of Müller cells and their basal lamina

The additional components of the eyeball are the **aqueous humor**, a fluid; the **vitreous body**, a gel; and the **lens**, all of which serve as parts of the refractive media. The aqueous humor, located in the posterior and anterior chambers of the eye, and the vitreous body, located behind the lens of the eye,

are also important in providing nutrients to the avascular lens and cornea.

Accessory structures of the eye include the conjunctiva, eyelids, and lacrimal gland. The **conjunctiva** is a transparent mucous membrane that lines the eyelids and reflects on the eye. The **eyelids** contain modified sebaceous glands, the **meibomian glands**, which are responsible for altering the surface tension of the watery tears, thus slowing evaporation. The **lacrimal glands** secrete tears, a complex fluid composed of water, proteins, salts, peptides, and other organic molecules, which keep the conjunctiva and cornea moist. **Tears** also contain **lysozyme**, an antibacterial enzyme.

Ear

The **ear** functions in the reception of sound as well as in the perception of the orientation of the head and therefore the body in relation to the directional forces of gravity (see Graphic 19-2). To perform both functions of hearing and equilibrium (balance), the ear is subdivided into the external, middle, and inner ears.

- The **external ear** is composed of a cartilaginous, skin-covered **auricle** (pinna) and the **external auditory meatus**, with its cartilaginous outer and bony inner aspects, whose internal extent is separated from the middle ear by the thin **tympanic membrane**.
- The **tympanic cavity** of the **middle ear** houses the three **auditory ossicles**: the outermost **malleus** (hammer), the middle **incus** (anvil), and the innermost **stapes** (stirrup). This cavity is connected to the **nasopharynx** via the cartilaginous **auditory** (**eustachian**) **tube**, which permits equalization of atmospheric pressures on either side of the tympanic membrane. Sound waves are funneled by the auricle to the tympanic membrane, whose vibrations are amplified and transmitted by the movements of the ossicles to the **oval window** of the inner ear's **cochlea**.
- The **bony labyrinth** of the **inner ear**, subdivided into the **semicircular canals**, **vestibule**, and **cochlea**, is filled with perilymph. Loosely contained within it and within all of its subdivisions is the endolymph-containing **membranous labyrinth**.
    - The inner ear, concerned with both hearing and balance, is housed within the petrous portion of the temporal bone. The region closest to the middle ear, the **bony cochlea**, houses the apparatus responsible for hearing, whereas its deeper aspect contains the structures responsible for

vestibular function (balance).

- The bony cochlea contains the **endolymph-filled** cochlear duct, which is surrounded by **perilymph**, housed in the **scala vestibuli** (located superiorly) and the **scala tympani** (positioned inferiorly). The two scalae communicate with each other via a small slit-like opening known as the **helicotrema**.
- Within the **cochlear duct** is the **spiral organ of Corti**, the apical aspects of whose **inner** and **outer hair cells** are in close association with the **tectorial membrane**. Vibrations of the **basilar membrane**, on which the hair cells stand, induced by disturbances in the perilymph, result in stimulation of the **cochlear nerves** by the hair cells. Dendrites of the cochlear nerves lead to the spiral ganglion located in the modiolus. Oscillations set in motion at the **oval window** are dissipated at the secondary tympanic membrane covering the **round window** of the cochlea. The hair cells, associated with the tectorial membrane, are responsible for transducing sound (reaching them in the form of pressure waves) into electrical signals transmitted to the brain.
- The bony labyrinth also contains the endolymph-filled **utricle**, **saccule**, and the three **semicircular canals**, membranous structures responsible for balance and orientation in three-dimensional space.

The principal functional components of the utricle and saccule, oriented perpendicularly to each other, are known as **maculae**. These structures house **neuroepithelial hair cells** whose **microvilli** and **kinocilia** (nonmotile cilia) project into the otolith-containing proteinaceous **otolithic membrane**. The utricle and saccule respond to linear acceleration.

A similar collection of hair cells is located on the **crista ampullaris** of the ampulla of each semicircular canal. The microvilli and kinocilia of these neuroepithelial cells also project into a proteinaceous material known as the **cupula**, which contains no otoliths. Since each semicircular canal is oriented perpendicular to the other two, angular acceleration along any of the three axes is registered and interpreted as a vector in three dimensions.

Histophysiology

I. EYE

A. The eyeball

The **eyeball** functions as the photosensitive organ responsible for vision. It receives light through the **cornea**, which is subsequently focused on the **retina** via the **lens**. It is here that specialized cells (**rods** and **cones**) sense the light and those points of sensations are assembled and relayed for transmission to the brain via the **optic nerve**.

The aqueous humor, a plasma filtrate produced by the cells covering the ciliary processes, passes from the posterior chamber of the eye into the anterior chamber via the opening between the lens and the pupil.

The wall of the eyeball is composed of three tunics:

- the **tunica fibrosa**,
- the **tunica vasculosa**, and
- the **tunica retina**.

The tunica retina is responsible for **photoreception**. The retina displays 10 distinctive layers (see Table 19-2), whose cells receive images that they partially interpret and relay via the optic nerve to the brain for further interpretation. The two deepest layers, the retinal pigment epithelium and the layer of rods and cones, bear the major responsibility for photoreception.

Retinal pigment epithelium functions in **esterifying vitamin A** and transporting it to the rods and cones, **phagocytosing** the shed tips of rods and cones, and **synthesizing melanin**, which absorbs light after rods and cones have been stimulated.

1. Rods

Rods are sensitive to low light intensity and possess many flattened discs containing **rhodopsin** (an integral membrane protein, **opsin**, bound to **retinal**, the aldehyde form of **vitamin A**) in their outer segment. When light is absorbed by rhodopsin, it dissociates into **retinal** and **opsin** (bleaching), permitting diffusion of bound $\mathbf{Ca^{2+}}$ into the outer segment. Excess levels of $\mathbf{Ca^{2+}}$ hyperpolarize the cell by closing Na^+ channels, thus preventing the entry of Na^+ into the cell. The electrical potential thus generated is relayed to other rods via gap junctions and then along the pathway to the optic nerve. Dissociated retinal and opsin reassemble, and the Ca^{2+} ions are recaptured, establishing a normal resting potential.

2. Cones

Cones, sensitive to light of high intensity, producing **greater visual acuity**, are much more numerous than rods, and they produce **iodopsin**, the photopigment responsible for distinguishing color. Three different moieties of opsin are sensitive to either red, green, or blue light. The mechanism of transducing photoenergy into electrical energy for transmission to the brain via the optic nerve is similar to that described in the rods.

3. Impulse Generation and Transmission in the Retina

Rods and cones are either stimulated (on) or inhibited (off) by light, that is, they indicate the location of a light pixel and, in the case of cones, its color.

- Dendrites of 10 different types of **bipolar cells** receive information from the rods and cones, and then this information is conveyed by the axons of the bipolar cells into specific strata of the **inner plexiform layer** of the retina.
- The further transmission of the impulses is monitored and modulated by one or more of the 27 types of **amacrine cells**, whose axons can span several millimeters or just a few micrometers of the retinal expanse.
- The outer layer of the retina contains 12 types of **ganglion cells** whose interactions with bipolar cells and amacrine cells result in the transmission of 12 different moving images (a continuous moving stream that resembles a film strip but is not created frame by frame) of the same scene via the optic nerve to the visual cortex of the brain for further analysis, assembly, and interpretation.
- These moving images are very different from each other, in that some consist of highlights, others consist of line drawings of outlines, and still others generate shadows.
- It is the function of the visual cortex to assemble these movies into the world that we recognize.

It must be stressed that this is a simplified description of some of the current concepts of vision that will certainly be modified as more information is gained from research in this field.

4. Melanopsin-containing Ganglion Cells

An additional type of ganglion cells, that make up less than 3% of the ganglion cell population, appear to function in the establishment of the circadian rhythm.

- These ganglion cells possess the light-sensitive pigment melanopsin that responds to blue light even in individuals who are blind.

- The axons of these ganglion cells project to the suprachiasmatic nucleus, the region of the brain responsible for the regulation of circadian rhythm.
- It appears, then, that the suprachiasmatic nucleus receives information from these specialized ganglion cells of the retina as to when there is daylight.

5. Optic Disc and Fovea Centralis

The **optic disc**, the region where the optic nerve exits the eyeball, contains neither cones nor rods; consequently, it represents and is called a **blind spot**. Just lateral to the blind spot is the **fovea centralis**, a depression in the wall of the eyeball. The fovea contains mostly cones that are packed so tightly that not all layers of the retina are present. **Visual acuity** is the greatest in the fovea centralis.

B. Accessory Structures

Accessory structures of the eye include the conjunctiva, eyelids, and lacrimal gland.

- The **conjunctiva** is a transparent mucous membrane that lines the eyelids and reflects onto the surface of the eye.
- The **eyelids** contain modified sebaceous glands, known as the **meibomian glands**, which are responsible for altering the surface tension of the watery tears, thus slowing evaporation.
- The **lacrimal glands** secrete tears, which keep the conjunctiva and cornea moist.
    - **Tears** also contain **lysozyme**, an antibacterial enzyme.

II. EAR

The **ear** is composed of three parts:

- the **external ear** (pinna and external acoustic meatus), which receives the sound waves;
- the **middle ear** (containing the bony ossicles), which transmits the sound waves; and
- the **inner ear** (containing the cochlea), where sound waves are transduced into nerve impulses and the sensation of equilibrium/dysequilibrium is perceived by the vestibular apparatus.

The **tympanic membrane** (i.e., the **eardrum**), located at the deepest aspect of the external acoustic meatus, separates the external from the middle ear. This membrane is responsible for the transduction of sound waves into mechanical vibrations that will be transmitted by the bony ossicles. The tympanic cavity of the middle ear contains the **malleus**, **incus**, and **stapes** (bony ossicles), connected in series to each other housed between the tympanic membrane and the **oval window** of the bony wall. The ossicles amplify and translate movements of the tympanic membrane to the oval window.

A. Sense of Hearing

The **cochlear duct** contains the **spiral organ of Corti**, which is bordered by the **scala vestibuli** and the **scala tympani** (both scalae contain perilymph and communicate at the **helicotrema**).

The **vestibular membrane** located between the scala vestibuli and the cochlear duct functions to maintain the **high ion gradient** between the perilymph and endolymph.

- The **spiral organ of Corti** (see Table 19-3), sitting on the **basilar membrane**, contains, among supporting cells, neuroepithelial **inner** and **outer hair cells** whose free ends are embedded in the gel-like **tectorial membrane**.
    - Sound transmission/conduction via the tympanic membrane and ossicle to the oval window sets waves translated to the oval window and sets the perilymph of the scala tympani in motion, which displaces the basilar membrane, thus moving the hair cells but not the tectorial membrane.
        - Bending of the hair cells causes them to release neurotransmitter substance, exciting the **bipolar cells** of the spiral ganglion, resulting in transmission of the impulse to higher centers of the brain.
        - Although the basilar membrane vibrates at many frequencies, certain regions vibrate optimally at specific frequencies.
        - For example, low-frequency sound waves are detected farther away from the oval window. It should be noted that loud sounds, such as those at rock concerts, create a great deal of energy within the hearing mechanism, such that it may take 2 or 3 days for the energy to be completely dissipated and the buzzing to stop.

Table 19-3 Cells of the Spiral Organ of Corti	
Cells	**Function**
Border cells	Support the inner aspect of the organ of Corti
Cells of Böttcher	Unclear
Cells of Claudius	Unclear
Cells of Hensen	Support the outer aspect of the organ of Corti
Inner hair cells	Transduction of impulses to bipolar cells of the spiral ganglion
Inner pillar cells	Form the medial wall of the inner tunnel and support the hair cells
Inner phalangeal cells	Surround and support the inner hair cells
Outer hair cells	Transduction of impulses to bipolar cells of the spiral ganglion
Outer phalangeal cells	Support the outer hair cells and their associated nerve fibers
Outer pillar cells	Form the lateral wall of the inner tunnel and support the hair cells

B. Vestibular Apparatus

The **bony labyrinth** of the inner ear, subdivided into the **semicircular canals**, **vestibule**, and **cochlea**, is filled with perilymph. Loosely contained within it and all of its subdivisions is the endolymph-containing **membranous labyrinth**.

- Movements of the fluid environment within this system are perceived by apical hairs of specialized sensory cells contained within the membranous labyrinth and ultimately transduced to electrical impulses for transmission to the brain.
- The **saccule** and **utricle**, specialized structures of the membranous labyrinth in the vestibule, contain **type I** and **type II hair cells** (**neuroepithelial cells** containing many **stereocilia** and a single **kinocilium**), whose free ends are embedded in the **otolithic membrane** containing calcium carbonate crystals known as **otoliths** (**otoconia**).
    - **Static equilibrium** and **linear acceleration** are determined by movements (or the lack of movements) in the stereocilia or kinocilia of these hair cells.
    - Threshold bending of the stereocilia or kinocilia will depolarize the hair cells, which, in turn, relay (via neurotransmission) information to the processes of primary vestibular neurons located in Scarpa's ganglion (vestibular ganglion).
- **Semicircular ducts**, specializations of the membranous labyrinth in the semicircular canals, contain **neuroepithelial hair cells** located in the **cristae ampullares** (sensory regions) of the **ampullae**.

- Free ends of these hair cells have stereocilia that are embedded in a viscous glycoprotein known as the **cupula**.
- Movement of the endolymph bathing the cupula depolarizes the hair cells, which, in turn, alters the activity in the synaptic endings associated with the base of the hair cells.
- This process is sensitive to **rotational acceleration** in any of the three directions of orientation of the semicircular canals.
- Thus, these structures are responsible for the vestibular sensations of balance and orientation.
- The **endolymphatic sac** (terminal end of the **endolymphatic duct**) contains phagocytic cells in its lumen and may function in **resorption of endolymph**.

CLINICAL CONSIDERATIONS

Blue Eye Color

Until approximately 6,000 to 10,000 years ago, every human being had brown eyes; then, a small mutation in the switch that turned off OCA2 gene resulted in the inability of that individual to manufacture P protein in the iris. Protein P is involved in melanin formation; thus, the person with this particular mutation was able to synthesize melanin normally except in the iris, and, instead of having brown eyes, that person's eyes were blue. Thus, it is believed that all blue-eyed individuals are descendants of that one person born in the 6th to 8th millennium BCE.

Myopia and Hyperopia

As an individual ages, the longitudinal axis of the eye changes, as may the curvature of the cornea, and the lens, instead of focusing the image on the retina, focuses it either in front of the retina (**myopic vision**) or behind the retina (**hyperopic vision**). The condition may be corrected with lenses (eyeglasses or contact lenses) or by refractive surgery, assisting the lens in focusing on the retina.

Glaucoma

Glaucoma is a condition of high intraocular pressure caused by an obstruction that prevents the aqueous humor from exiting the anterior chamber of the eye.

If left untreated, the pressure damages the optic nerve to such an extent that blindness may result.

Cataract

Cataract, a common condition of aging, is caused by excessive UV radiation and by pigments and other substances accumulating in the lens, making it opaque and thus impairing vision. This condition may be corrected by excising the lens and replacing it with a plastic lens.

This photomicrograph is from the lens of an older patient who presented with age-related cataract. Observe the presence of cortical extracellular clefts and globules. (Reprinted from Mills SE, et al., eds. Sternberg's Diagnostic Surgical Pathology, 6th ed. Philadelphia: Lippincott Williams & Wilkins, 2015. p. 1081, with permission.)

Detached Retina

Detached retina may result from a trauma in which the neural and pigmented layers of the retina become separated, resulting to ischemic damage to the neurons. This condition may cause partial blindness, but it may be corrected by surgical intervention.

Retinoblastoma

Retinoblastoma is a malignancy of the very young child, usually detected at about 2 years of age, although at the time of diagnosis the child may be 5 or 6 years old. Approximately a third of the cases have familial components, but at least 60% occur without a familial incidence. The tumor appears white with regions of calcification and yellow foci of necrosis. The tumor may spread by individual cells invading the optic nerve as well as the choroid. The patient has to lose the eyeball to prevent metastasis.

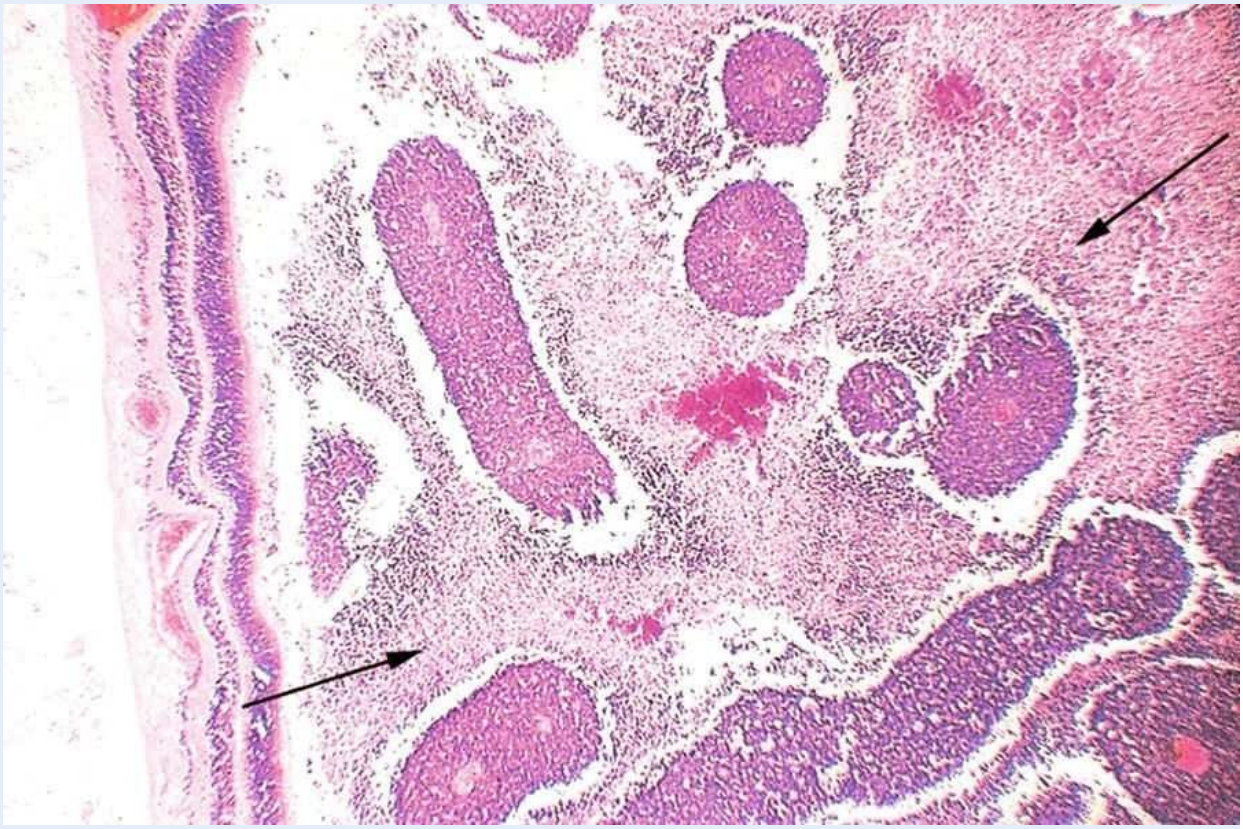

This photomicrograph is from the eyeball of a child with retinoblastoma. Observe the relatively normal retina on the left-hand side of the image. The *arrows* indicate regions of necrosis in a field of perivascular tumor cells. (Reprinted from Mills SE, et al., eds. Sternberg's Diagnostic Surgical Pathology, 6th ed. Philadelphia: Lippincott Williams & Wilkins, 2015. p. 1082, with permission.)

Conductive Hearing Loss

Conductive hearing loss may arise from a middle ear infection (otitis media),

an obstruction, or otosclerosis of the middle ear.

Nerve Deafness

Nerve deafness results from a lesion in the cochlear portion of the vestibulocochlear nerve (cranial nerve VIII). This condition may be the result of disease, prolonged exposure to loud sounds, and/or drugs.

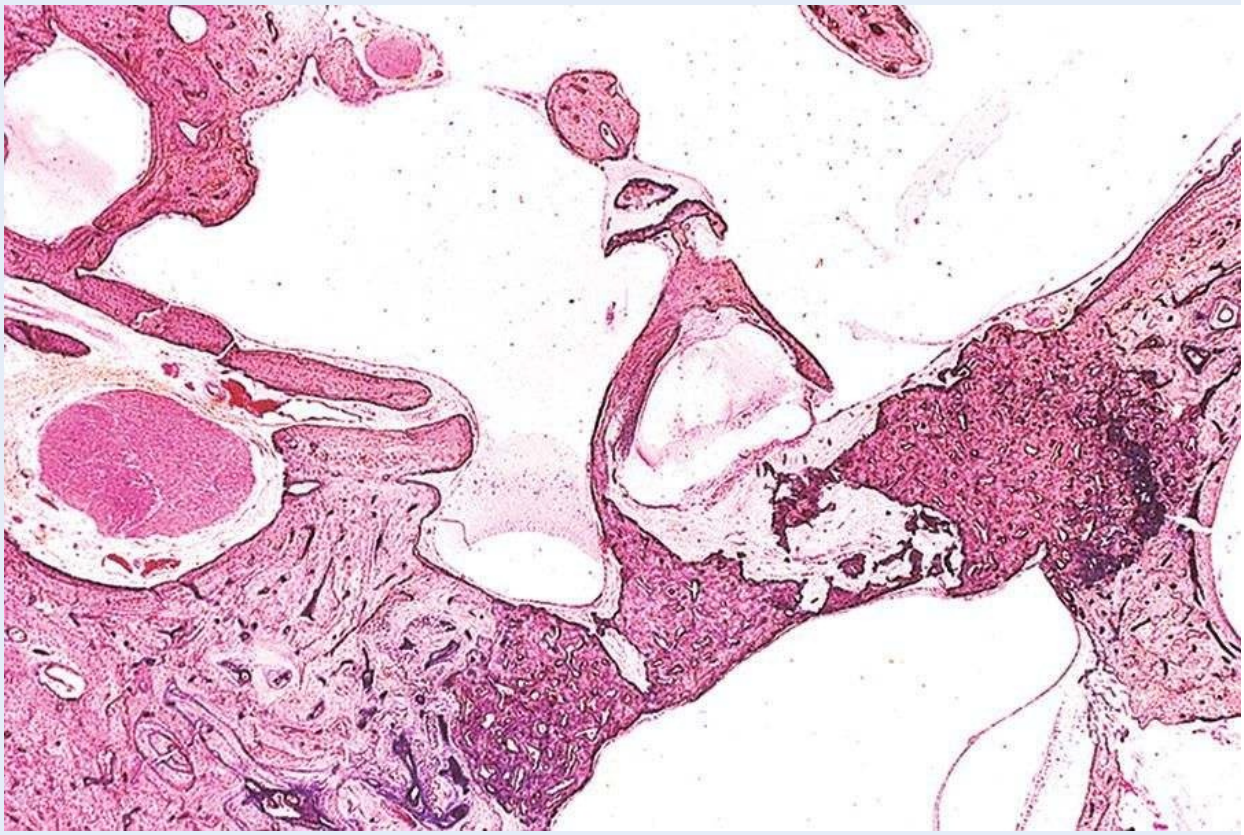

Observe that the footplate of the stapes is fixed to the densely sclerotic bone forming the perimeter of the oval window. (Reprinted from Mills SE, et al., eds. Sternberg's Diagnostic Surgical Pathology, 6th ed. Philadelphia: Lippincott Williams & Wilkins, 2015. p. 1037, with permission.)

Ménière's Disease

Ménière's disease is an inner ear disorder characterized by symptoms such as hearing loss due to excess fluid accumulation in the endolymphatic duct, vertigo, tinnitus, nausea, and vomiting. In severe cases, surgical treatment may be required.

Acoustic Neuroma

The condition known as **acoustic neuroma** is a benign tumor whose cells of origin are Schwann's cells of the vestibulocochlear nerve (cranial nerve VIII). It is manifested by loss of hearing, loss of balance, vertigo, and tinnitus. If the tumor is not treated early enough, it may involve other cranial nerves in its vicinity. Recent studies suggest the possibility that long-term exposures to the electromagnetic radiation emitted by cell phones may be a causative factor in the development of acoustic neuroma in susceptible individuals.

GRAPHIC 19-1 Eye

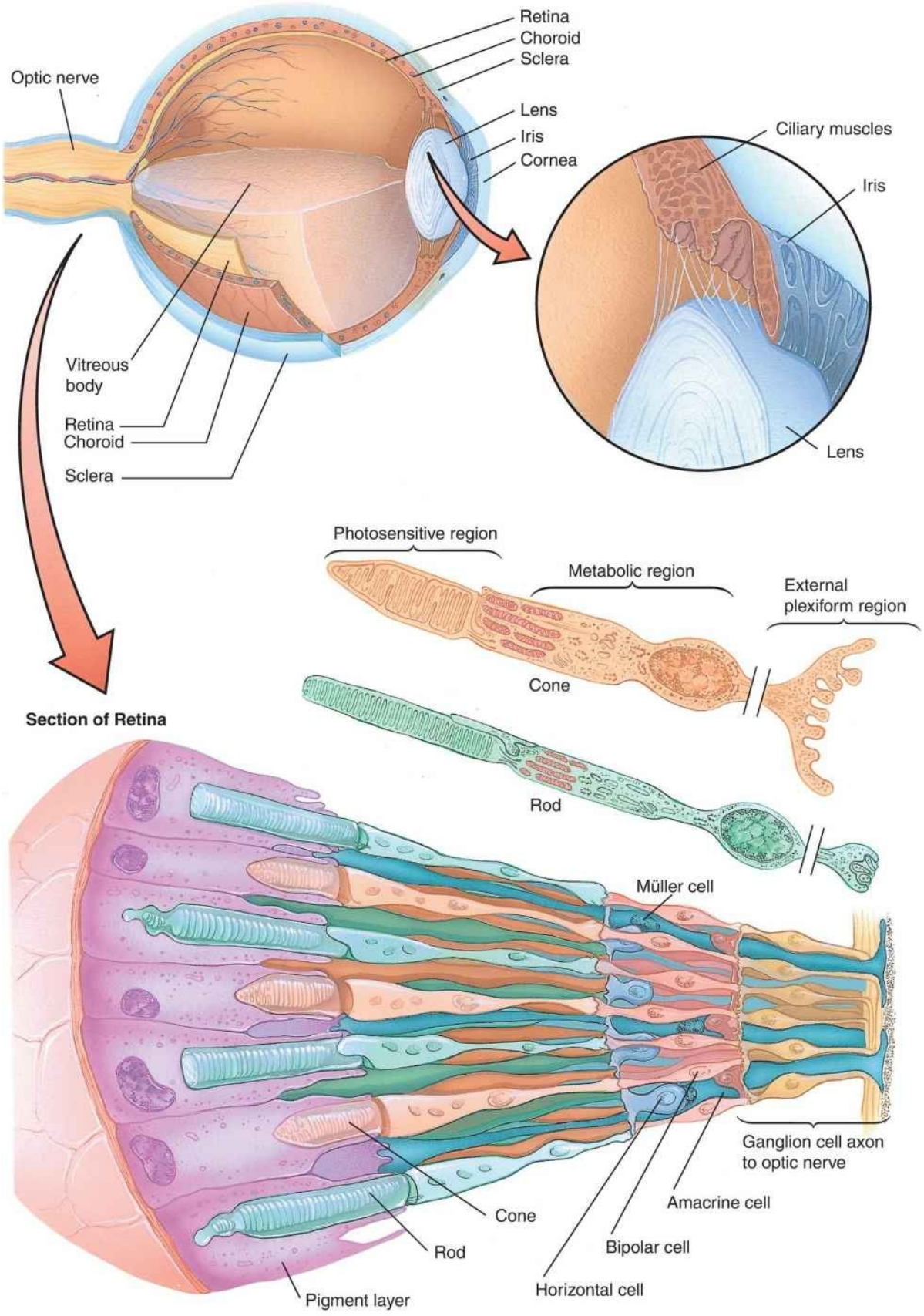
Retina
Choroid
Sclera
Optic nerve
Lens
Iris
Cornea
Ciliary muscles
Iris
Vitreous body
Retina
Choroid
Sclera
Lens
Photosensitive region
Metabolic region
External plexiform region
Cone
Rod
Section of Retina
Müller cell
Ganglion cell axon to optic nerve
Amacrine cell
Cone
Bipolar cell
Rod
Horizontal cell
Pigment layer

GRAPHIC 19-2 Ear

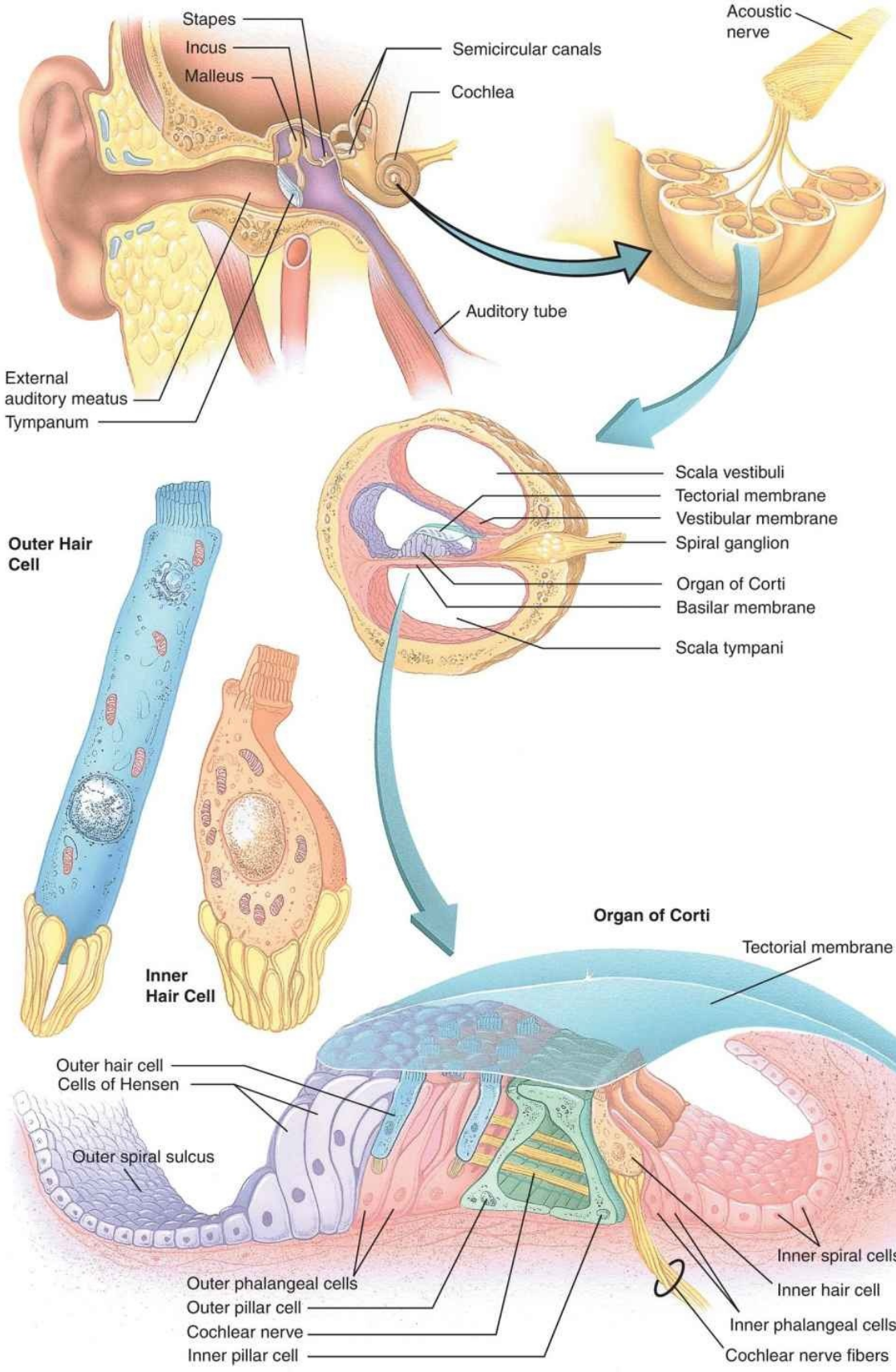
Stapes
Incus
Malleus
Semicircular canals
Cochlea
Acoustic nerve
Auditory tube
External auditory meatus
Tympanum
Scala vestibuli
Tectorial membrane
Vestibular membrane
Spiral ganglion
Organ of Corti
Basilar membrane
Scala tympani
Outer Hair Cell
Inner Hair Cell
Organ of Corti
Tectorial membrane
Outer hair cell
Cells of Hensen
Outer spiral sulcus
Outer phalangeal cells
Outer pillar cell
Cochlear nerve
Inner pillar cell
Inner spiral cells
Inner hair cell
Inner phalangeal cells
Cochlear nerve fibers

PLATE 19-1 Eye, Cornea, Sclera, Iris, and Ciliary Body

FIGURE 1 Cornea. Monkey. Paraffin section. ×132.

The cornea is a multilayered, transparent structure. Its anterior surface is covered by a stratified squamous nonkeratinized **epithelium** (Ep) on the right-hand side of the image, deep to which is a thin, acellular Bowman's membrane. The bulk of the cornea, the **stroma** (St), is composed of regularly arranged **collagen fibers** (CF) and intervening fibroblasts, whose **nuclei** (N) are readily evident. The posterior surface of the cornea is lined by a simple squamous-to-cuboidal **epithelium** (Ep) on the left-hand side of the image. A thin, acellular Descemet's membrane lies between the simple epithelium and the Dua layer. *Inset*. **Cornea. Monkey. Paraffin section.** ×270. A higher magnification of the anterior surface displays the stratified squamous **epithelium** (Ep) as well as the acellular **Bowman's membrane** (BM). Note the regularly arranged bundles of **collagen fibers** (CF) and intervening **fibroblasts** (F), whose nucleus is labeled by the lead line.

FIGURE 2 Sclera. Monkey. Paraffin section. ×132.

The sclera is similar to and continuous with the cornea, but it is not transparent. Note that the **epithelium** (Ep) of the conjunctiva covers the anterior surface of the sclera. Deep to the epithelium is the loose **episcleral tissue** (ET), whose small **blood vessels** (BV) are evident. The **stroma** (St) is composed of thick **collagen fiber** (CF) bundles, between which numerous **fibroblasts** (F) can be seen. The deepest layer of the sclera is the **suprachoroid lamina** (SL), whose **melanocytes** (M) containing dark melanin pigment characterize this layer.

FIGURE 3 Iris. Monkey. Paraffin section. ×132.

The iris is a pigmented diaphragm that delineates the **pupil** (P) of the eye. It separates the **anterior chamber** (AC) from the **posterior chamber** (PC). The iris is composed of three layers: an outer discontinuous layer of melanocytes and

fibroblasts; the intermediate **fibrous layer** (FL), housing **pigment cells** (Pc) and fibroblasts; and the posterior double-layered **pigmented epithelium** (PEp). The **sphincter** (sM) and dilatator muscles are composed of smooth muscle and smooth muscle–like myoepithelial cells, respectively. The pupillary region of the iris contacts the **capsule** (Ca) of the lens in living individuals.

FIGURE 4 Ciliary body. Monkey. Paraffin section. ×132.

The ciliary body is composed of **ciliary processes** (CP), projecting into the **posterior chamber** (PC), from which suspensory ligaments (zonular fibers) extend to the lens. The bulk of the ciliary body is composed of **smooth muscle** (SM) disposed more or less in three layers, not evident in this photomicrograph. Numerous **pigment cells** (Pc) are present in this region. Note that the epithelium of the ciliary body is composed of two layers: an **outer pigmented** (OP) and an **inner nonpigmented** (IN) epithelium. The narrow **vascular layer** (VL) intervenes between the epithelium and ciliary muscles. The base, or root, of the iris is anchored to the ciliary body.

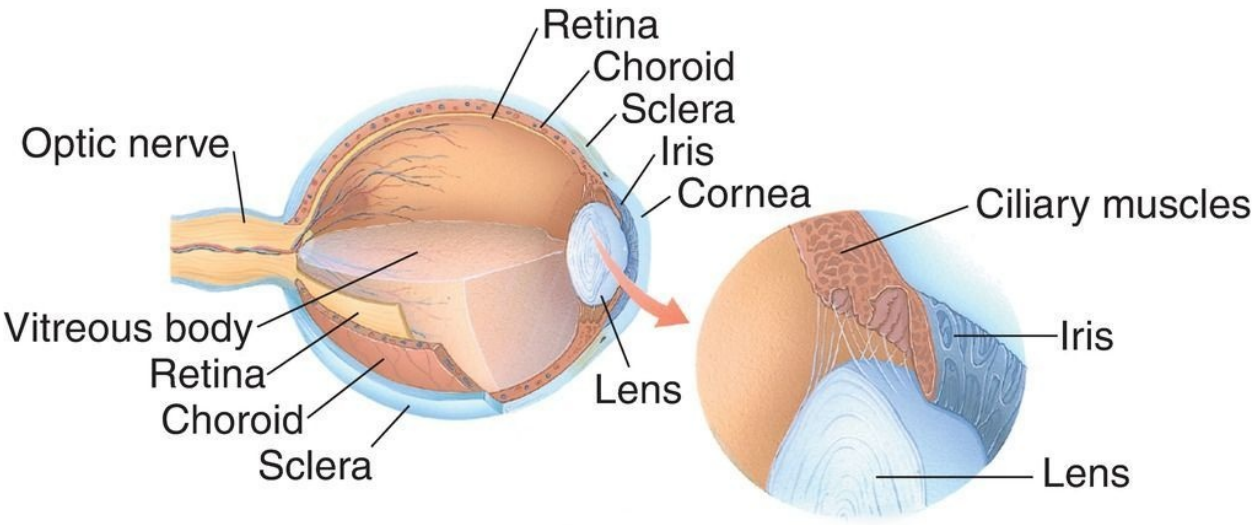

Eye, ciliary muscles, iris, and lens

KEY

AC	anterior chamber	**FL**	fibrous layer	**PEp**	pigmented epithelium
BM	Bowman's membrane	**IN**	inner nonpigmented layer	**SEp**	squamous epithelium
BV	blood vessel			**SL**	suprachoroid lamina
Ca	capsule	**M**	melanocytes	**SM**	smooth muscle
CF	collagen fibers	**N**	nucleus	**sM**	sphincter muscle
CP	ciliary process	**OP**	outer pigmented layer	**St**	stroma
Ep	epithelium	**P**	pupil	**VL**	vascular layer
ET	episcleral tissue	**PC**	posterior chamber		
F	fibroblasts	**Pc**	pigment cells		

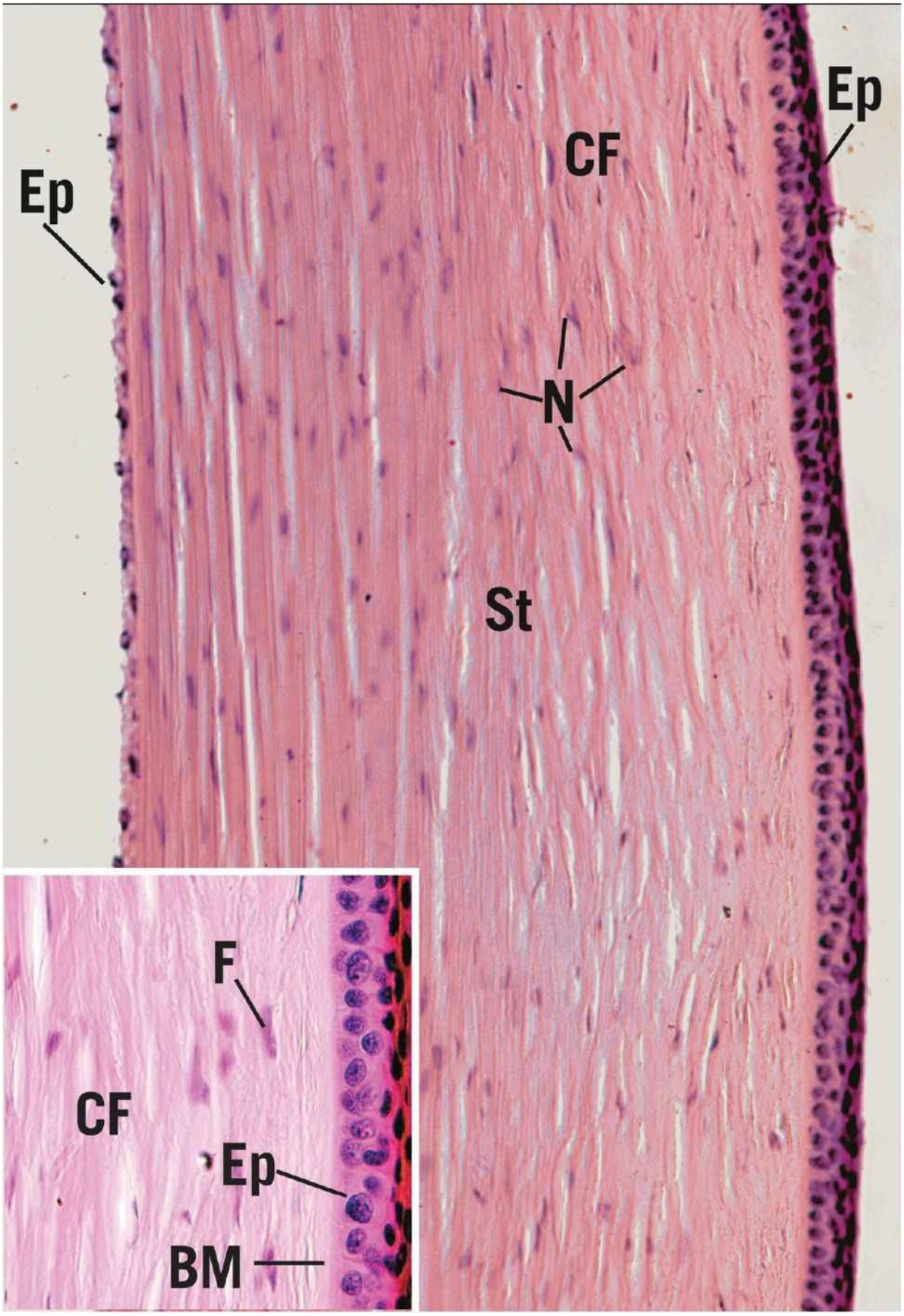
Ep
Ep
CF
N
St
F
CF
Ep
BM

FIGURE 1

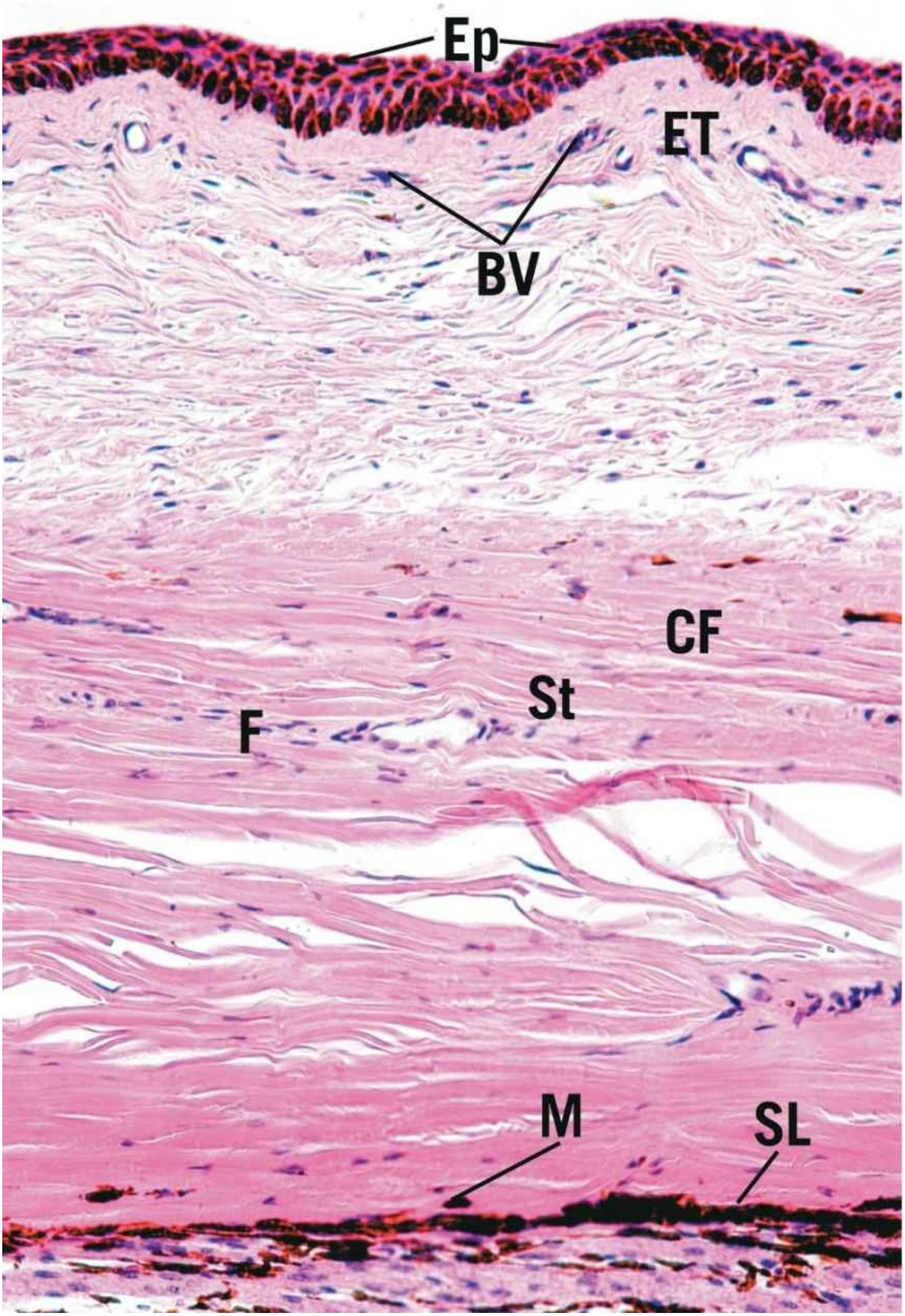
Ep
ET
BV
CF
St
F
M
SL

FIGURE 2

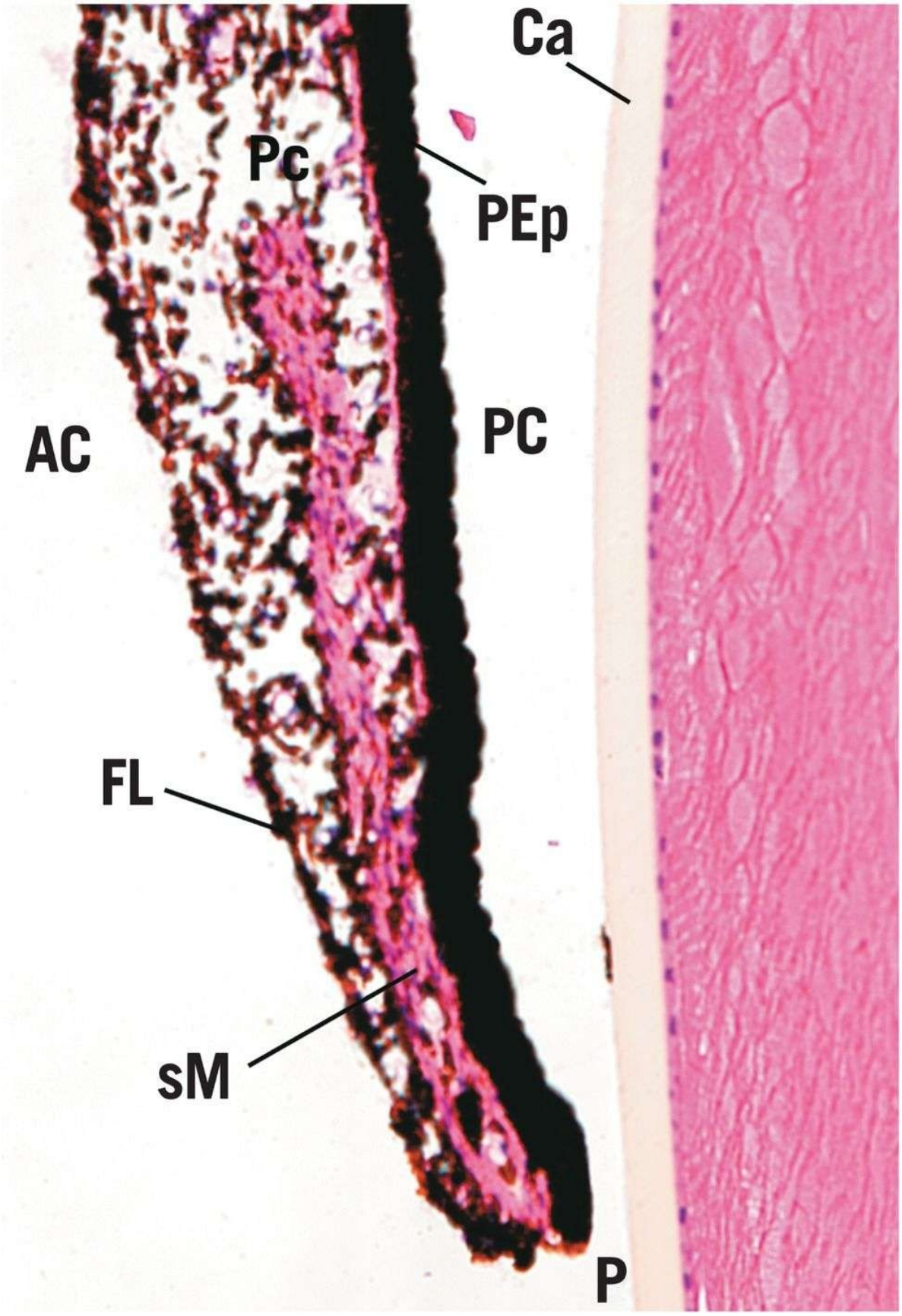
Ca
Pc
PEp
AC
PC
FL
sM
P

FIGURE 3

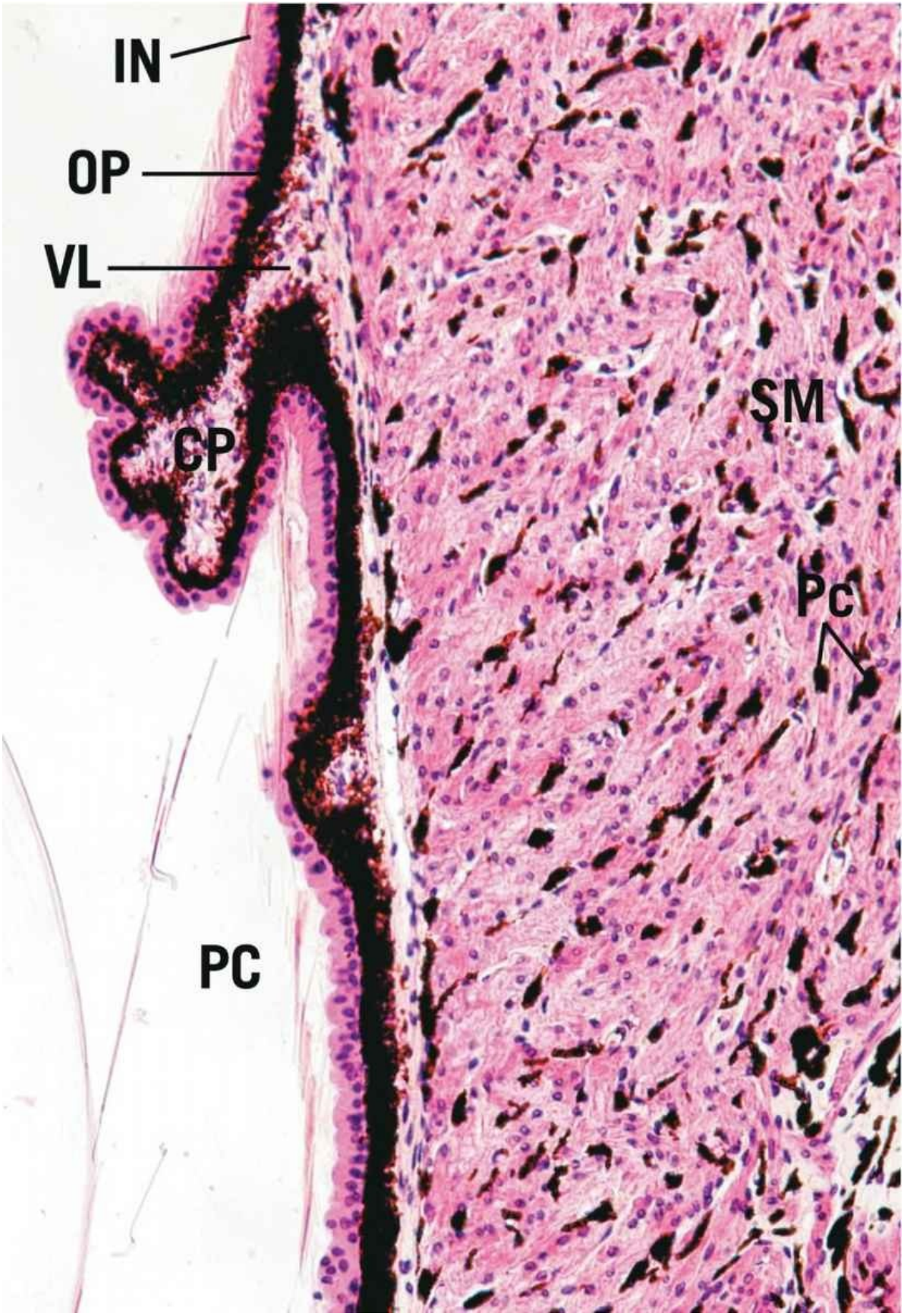
IN
OP
VL
CP
SM
PC
PC
PC

FIGURE 4

PLATE 19-2 Retina, Light, and Scanning Electron Microscopy

FIGURE 1 Tunics of the eye. Monkey. Paraffin section. ×14.

This survey photomicrograph is of an anterolateral section of the globe of the eye, as evidenced by the presence of the **lacrimal gland** (LG). Note that the three layers of the globe of the eye are extremely thin in relation to its diameter. The **sclera** (S) is the outermost layer. The pigment **choroid** (Ch) and multilayered **retina** (Re) are easily distinguishable even at this low magnification. The **posterior compartment** (PCo) lies behind the lens and houses the vitreous body. A region similar to the *boxed area* is presented at a higher magnification in Figure 2.

FIGURE 2 Retina. Pars optica. Monkey. Paraffin section. ×270.

The pars optica of the retina is composed of 10 distinct layers. The **pigment epithelium** (1), the outermost layer, is closely apposed to the vascular and pigmented **choroid** (Ch). Various regions of the **rods** (R) and **cones** (C) characterize the next 4 layers. These are the **lamina of rods and cones** (2), **external limiting membrane** (3), **outer nuclear layer** (4), and **outer plexiform layer** (5). The **inner nuclear layer** (6) houses the nuclear regions of the horizontal, amacrine, bipolar, and Müller cells. The **inner plexiform layer** (7) is a region of synapse formation, whereas the **ganglion cell layer** (8) houses the cell bodies of multipolar neurons and associated neuroglia. The centrally directed (toward the central nervous system) fibers of these ganglion cells form the **optic nerve fiber layer** (9), whereas the **inner limiting membrane** (10) is composed of the expanded processes of Müller cells along the inner surface of the eye. A region similar to the *boxed area* is presented in Figure 3, a scanning electron micrograph of the rods and cones.

FIGURE 3 Rods and cones. Monkey. Scanning electron

microscopy. ×6,300.

This scanning electron micrograph of the monkey retina displays regions of several **cones** (C) that display their thicker morphology and wider nuclear zone and of a few **rods** (R) whose diameter is narrower, with a thinner nuclear zone. The inner segments of the **lamina of rods and cones** (2), **external limiting membrane** (3), and outer nuclear layer (4) are clearly recognizable. The microvilli (Mv) noted in the vicinity of the external limiting membrane belong to the Müller cells, which were removed during specimen preparation. Observe the longitudinal ridges (*arrows*) along the surface of the inner segments. (From Borwein B, Borwein D, Medeiros J, McGowan J. The ultrastructure of monkey foveal photoreceptors, with special reference to the structure, shape, size, and spacing of the foveal cones. Am J Anat 1980;159:125–146.)

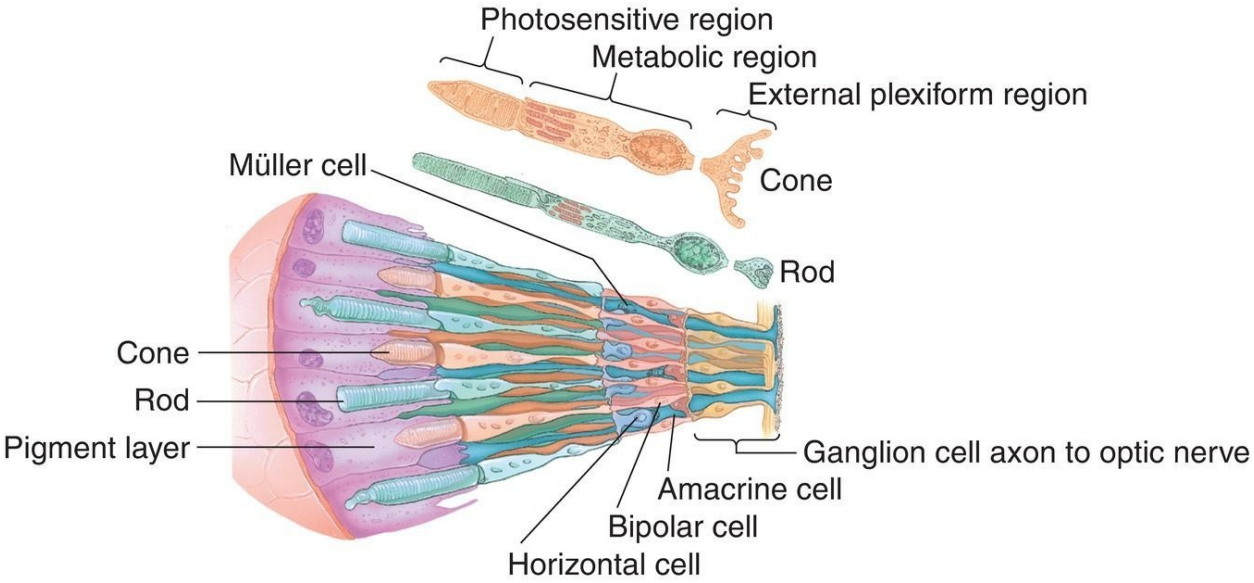

Section of retina

KEY

1	pigment epithelium	**6**	inner nuclear layer	**Ch**	choroid
2	lamina of rods and cones	**7**	inner plexiform layer	**LG**	lacrimal gland
		8	ganglion cell layer	**Mv**	microvilli
3	external limiting membrane	**9**	optic nerve fiber layer	**PCo**	posterior compartment
		10	inner limiting membrane	**R**	rods
4	outer nuclear layer			**Re**	retina
5	outer plexiform layer	**C**	cones	**S**	sclera

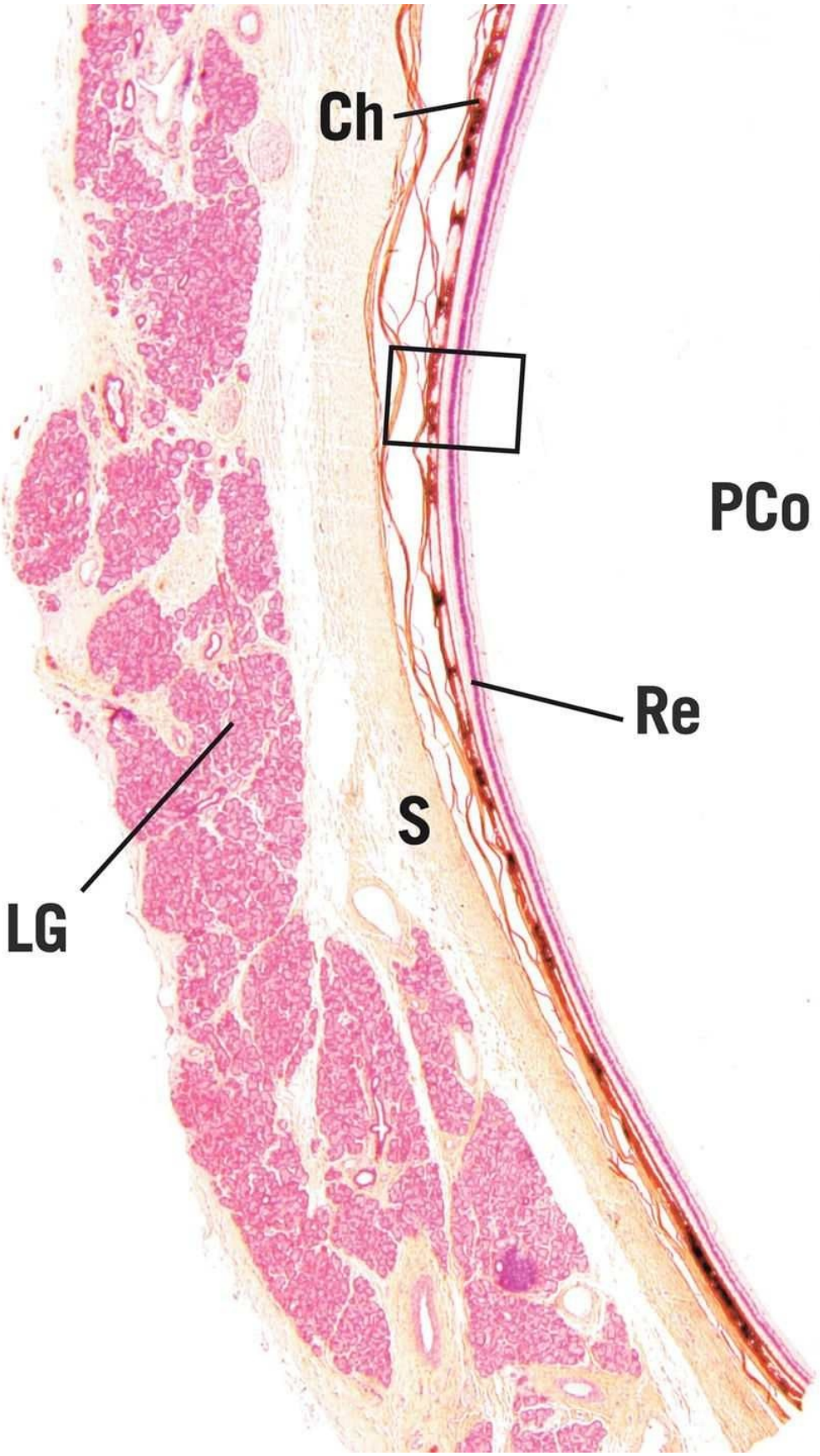
Ch
PCo
Re
S
LG

FIGURE 1

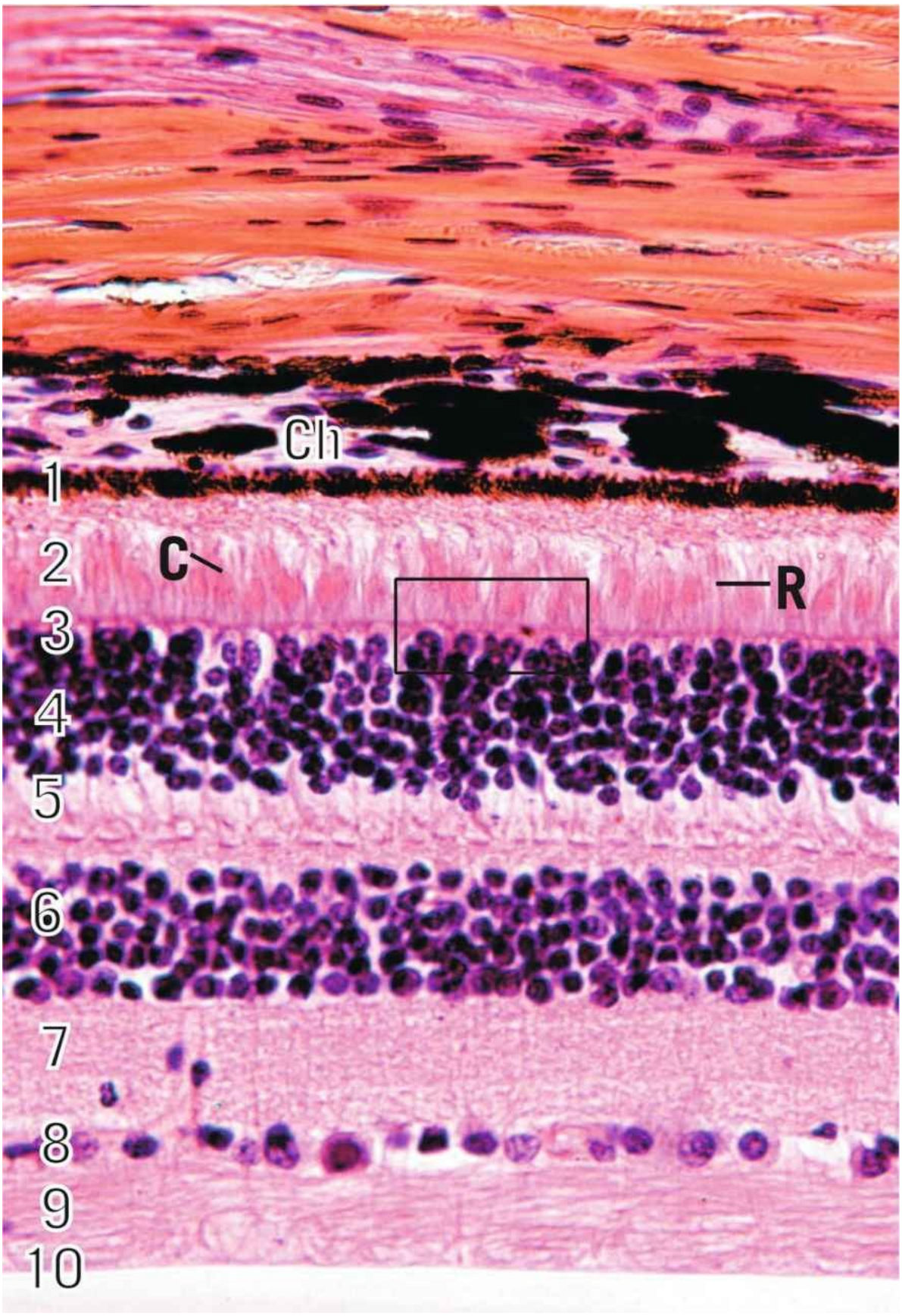
Ch
1
2
C
R
3
4
5
6
7
8
9
10

FIGURE 2

FIGURE 3

PLATE 19-3 Fovea, Lens, Eyelid, and Lacrimal Glands

FIGURE 1 Fovea centralis. Monkey. Paraffin section. ×132.

The retina is greatly reduced in thickness at the **fovea centralis** (FC) of the macula lutea. This is the region of greatest visual acuity, and **cones** (C) are the only photoreceptor cells in this area. Note that the retinal layers present are the **pigmented epithelium** (1), **lamina of cones** (2), **external limiting membrane** (3), **outer nuclear layer** (4), **outer plexiform layer** (5), **ganglion cell layers** (8), and **inner limiting membrane** (10). Due to the presence of numerous melanocytes, the vascular **choroid** (Ch) appears dark.

FIGURE 2a Lens. Monkey. Paraffin section. ×132.

The lens is a biconvex, flexible, transparent disc covered by a homogenous **capsule** (Ca), deep to which lies the simple cuboidal lens **epithelium** (Ep). The fibers (*arrows*), constituting the bulk of the lens, are composed of closely packed, hexagon-shaped cells whose longitudinal axes are oriented parallel to the surface. The lens is avascular, hence the absence of blood vessels. *Inset*. **Lens. Monkey. Paraffin section.** ×270. Note the presence of the homogeneous **capsule** (Ca) overlying the simple cuboidal lens **epithelium** (Ep).

FIGURE 2b Lens. Monkey. Paraffin section. ×132.

The equator of the lens displays the presence of younger cells that still possess their **nuclei** (N) and organelles but lose them as these cells mature. Note the **suspensory ligaments** (SL), **capsule** (Ca), and the lens **epithelium** (Ep).

FIGURE 3 Eyelid. Paraffin section. ×14.

The external aspect of the eyelid is covered by thin **skin** (Sk). The deep surface of the eyelid is lined by a stratified columnar epithelium, the **palpebral conjunctiva** (pC). The substance of the eyelid is formed by the thick connective tissue **tarsal plate** (TP) and **tarsal glands** (TG). Two skeletal muscles are associated with the upper eyelid, the circularly disposed **orbicularis oculi** (OO) and the longitudinally oriented levator palpebrae superioris. Although the latter muscle is not present in this photomicrograph, its connective tissue aponeurosis is evident (*arrow*). Eyelashes and the sebaceous **ciliary glands** (CG) are present at the free end of the lid.

FIGURE 4 Lacrimal gland. Monkey. Paraffin section. ×132.

Lacrimal glands are compound tubuloacinar glands, separated into lobes and **lobules** (Lo) by **connective tissue** (CT) elements. Since these glands produce a lysozyme-rich, watery secretion, they are composed of numerous **serous acini** (SA), as evidenced by the round, basally located **nuclei** (N) of the secretory

cells.

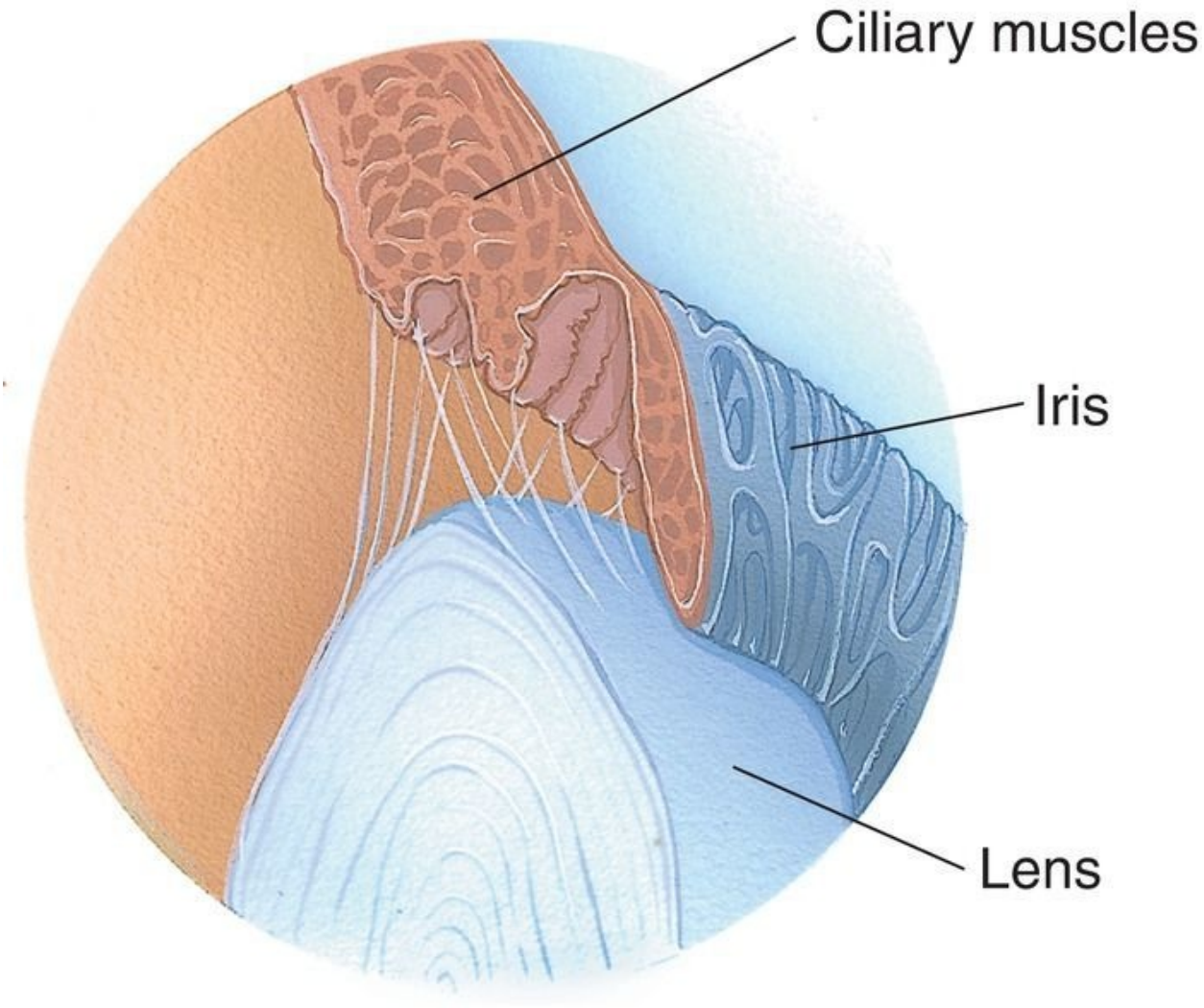

Ciliary muscles, iris, and lens

KEY

1	pigmented epithelium	**C**	cones	**OO**	orbicularis oculi
2	lamina of cones	**Ca**	capsule	**pC**	palpebral conjunctiva
3	external limiting membrane	**Ch**	choroid	**SA**	serous acini
		CG	ciliary gland	**Sk**	skin
4	outer nuclear layer	**CT**	connective tissue	**SL**	suspensory ligaments
5	outer plexiform layer	**Ep**	epithelium	**TG**	tarsal glands
8	ganglion cell layer	**FC**	fovea centralis	**TP**	tarsal plate
10	inner limiting membrane	**Lo**	lobule		
		N	nucleus		

1
2
3
4
5
8
FC
C
Ch
10

FIGURE 1

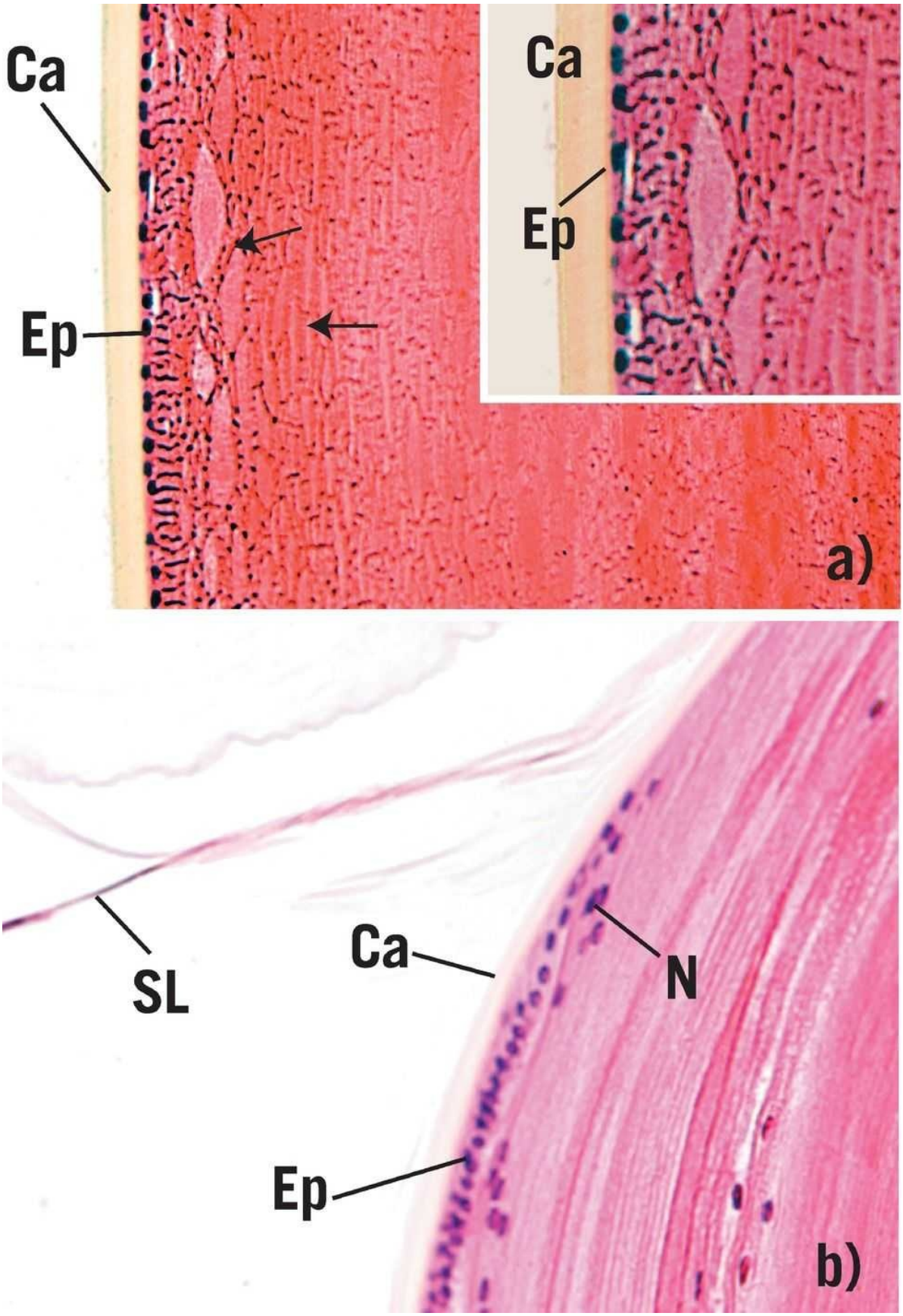
Ca
Ep
Ca
Ep
a)
SL
Ca
N
Ep
b)

FIGURE 2

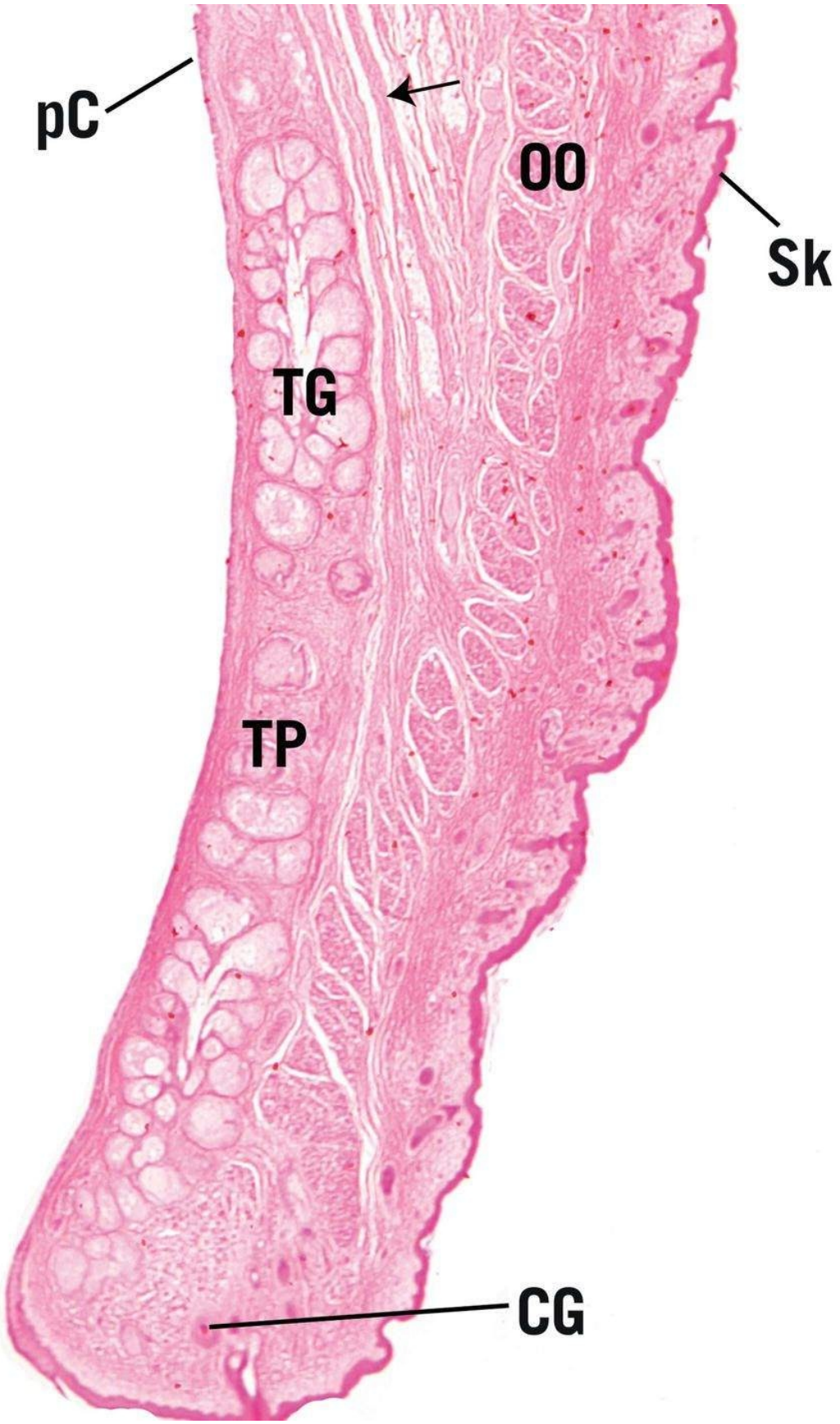
pC
OO
Sk
TG
TP
CG

FIGURE 3

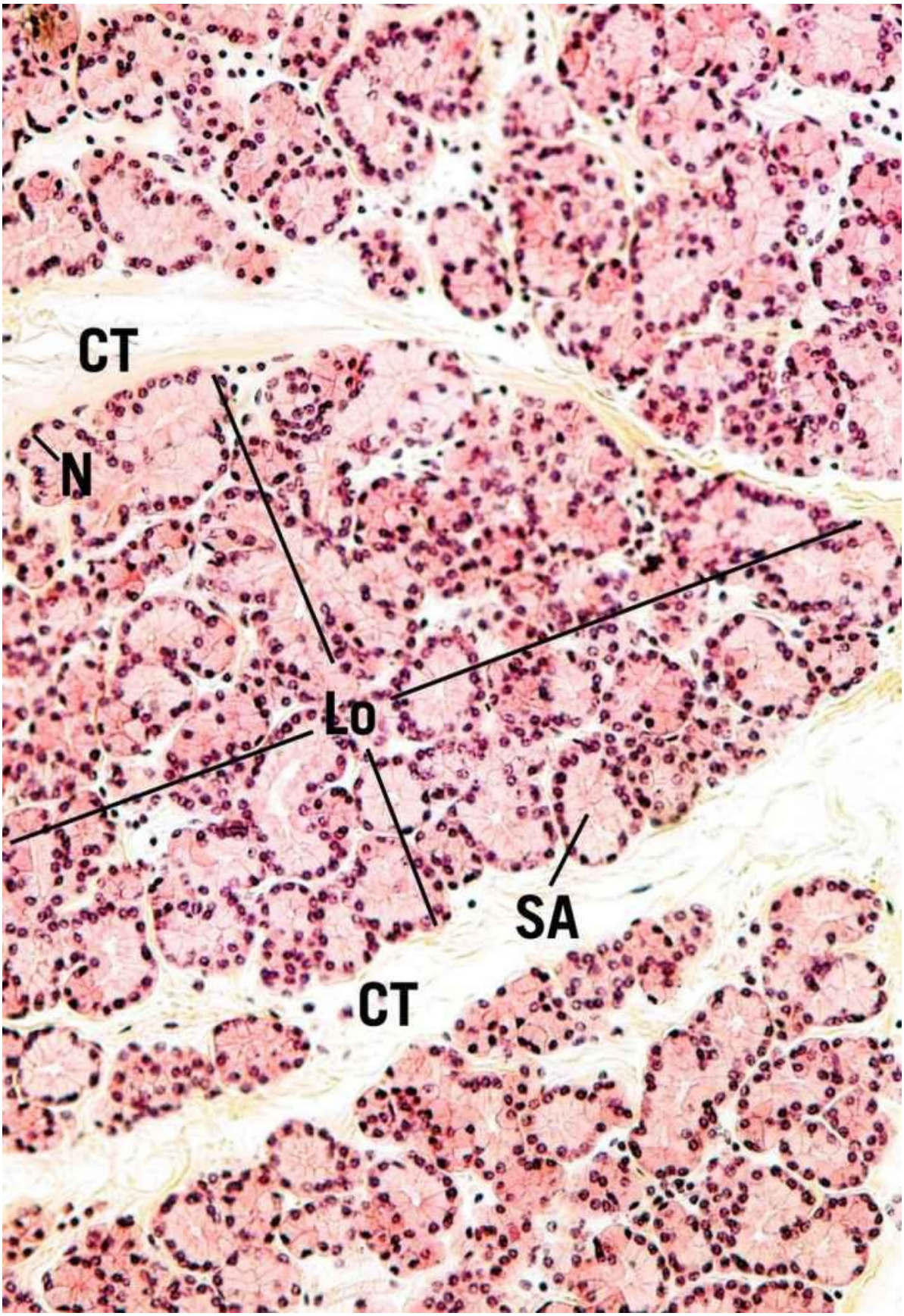
CT
N
Lo
SA
CT

FIGURE 4

PLATE 19-4 Inner Ear

FIGURE 1 Inner ear. Paraffin section. ×21.

This photomicrograph is a survey section of the petrous portion of the temporal bone displaying the various components of the inner ear. At the extreme right, note that the spirally disposed **bony cochlea** (BC) encases the endolymph-filled **cochlear duct** (CD) and the perilymph-filled **scala tympani** (ST) and **scala vestibuli** (SV). The apex of the cochlea displays the **helicotrema** (H), the space through which perilymph may be exchanged between the scala tympani and the scala vestibuli. Innervation to the **spiral organ of Corti** (OC), located within the cochlear duct, is derived from the **spiral ganglion** (SG), housed in the **modiolus** (M). Two cranial nerves, **vestibulocochlear** (VN) and **facial** (FN), are evident in this photomicrograph. The **vestibule** (V), as well as sections of the **ampullae** (A) of the semicircular canals containing the **crista ampullaris** (CA), is clearly recognizable. Finally, note one of the **auditory ossicles** (AO) of the middle ear. *Inset*. **Crista ampullaris. Paraffin section**. ×132. The **crista ampullaris** (CA) is housed within the expanded **ampulla** (A) of each semicircular canal. **Nerve fibers** (NF) enter the connective tissue core of the crista and reach the neuroepithelial **hair cells** (HC) that are supported by **sustentacular cells** (SC). Kinocilia and microvilli of the hair cells extend into the gelatinous **cupula** (Cu) associated with the crista.

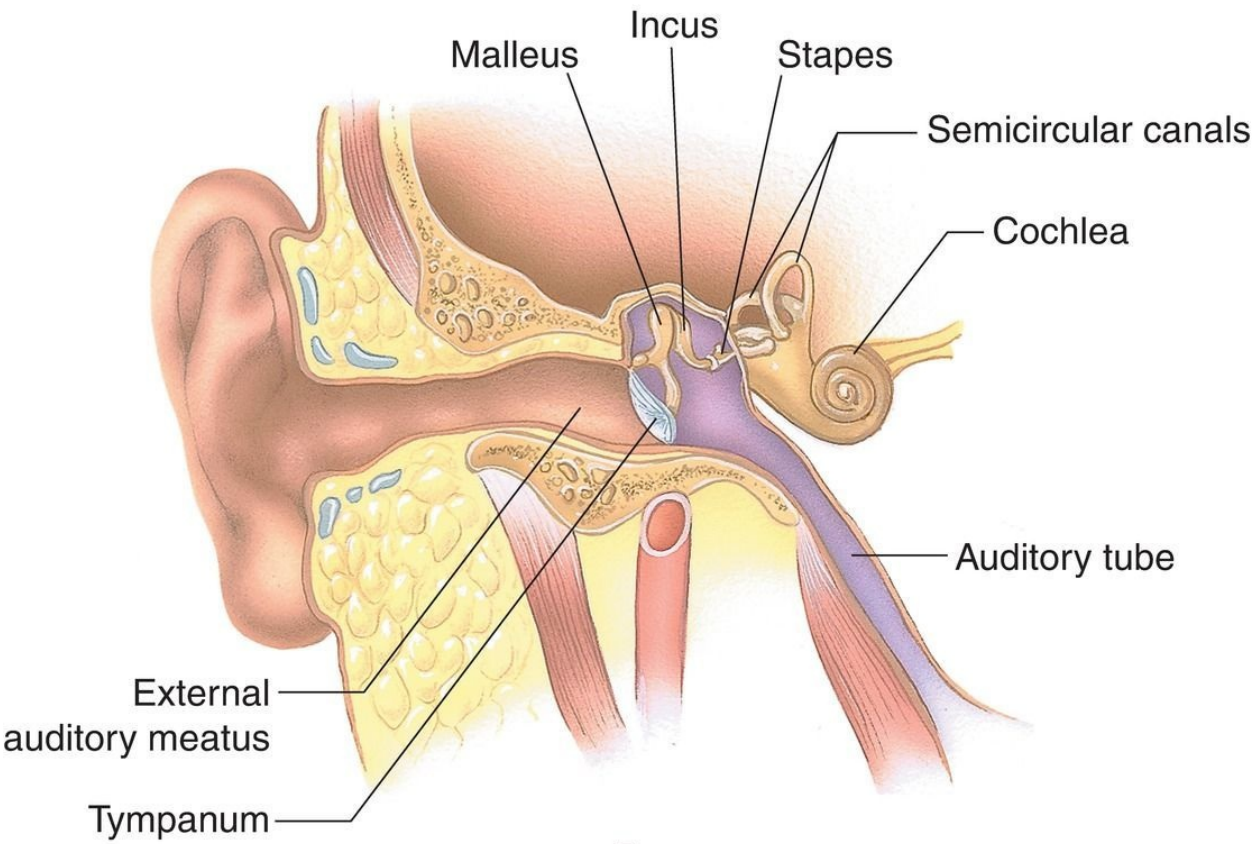

Ear

KEY

A	ampulla	**FN**	facial nerve	**SC**	sustentacular cells
AO	auditory ossicle	**H**	helicotrema	**SG**	spiral ganglion
BC	bony cochlea	**HC**	hair cells	**ST**	scala tympani
CA	crista ampullaris	**M**	modiolus	**SV**	scala vestibuli
CD	cochlear duct	**NF**	nerve fibers	**V**	vestibule
Cu	cupula	**OC**	spiral organ of Corti	**VN**	vestibulocochlear nerve

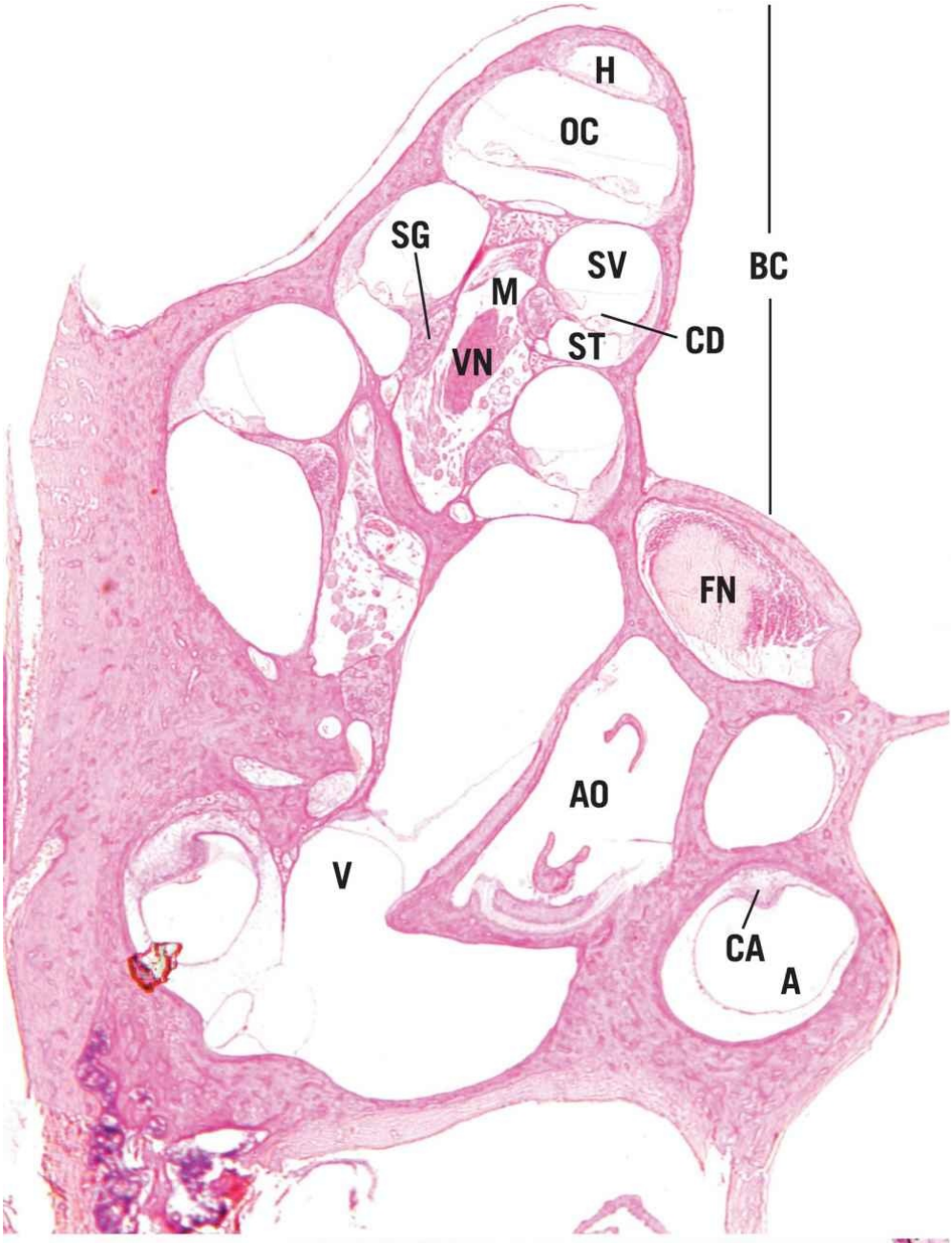
H
OC
SG
SV
BC
M
CD
ST
VN
FN
AO
V
CA
A

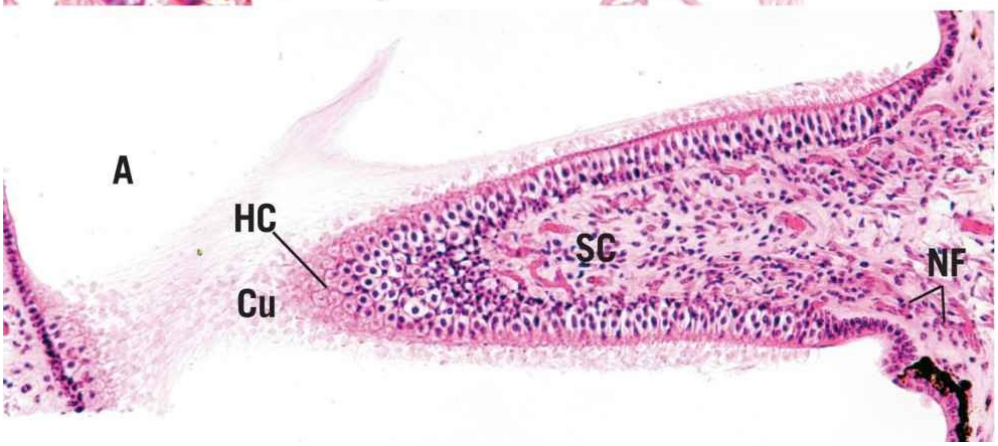
A
HC
SC
NF
Cu

FIGURE 1

PLATE 19-5 Cochlea

FIGURE 1 Cochlea. Paraffin section. ×211.

This photomicrograph is a higher magnification of one of the turns of the cochlea. Observe that the **scala vestibuli** (SV) and **scala tympani** (ST), enclosed in the **bony cochlea** (BC), are **epithelially** (Ep) lined spaces, filled with perilymph. The **cochlear duct** (CD), filled with endolymph, is separated from the scala vestibuli by the thin **vestibular membrane** (VM) and from the scala tympani by the **basilar membrane** (BM). Within the bony casing lies the **spiral ganglion** (SG), containing the large cell bodies (*arrows*) of primary sensory neurons. **Cochlear nerve fibers** (CNF) from the spiral ganglion traverse bony tunnels of the **osseous spiral lamina** (OL) to reach the hair cells of the **spiral organ of Corti** (OC). This structure, responsible for the sense of hearing, is an extremely complex entity. It rests on the basilar membrane, a taut, collagenous sheet extending from the **spiral ligament** (SL) to the **limbus spiralis** (LS). Attached to the limbus spiralis is the **tectorial membrane** (TM) (whose elevation in this photomicrograph is an artifact of fixation), which overlies the spiral organ of Corti. Observe the presence of the **stria vascularis** (Sv), which extends from the vestibular membrane to the **spiral prominence** (SP). The stria vascularis possesses a pseudostratified **epithelium** (Ep) composed of basal, dark, and light cells, which are intimately associated with a rich capillary network. It is believed that endolymph is elaborated by some or all of these cells. The morphology of the spiral organ of Corti is presented at a higher magnification in Plate 19-6.

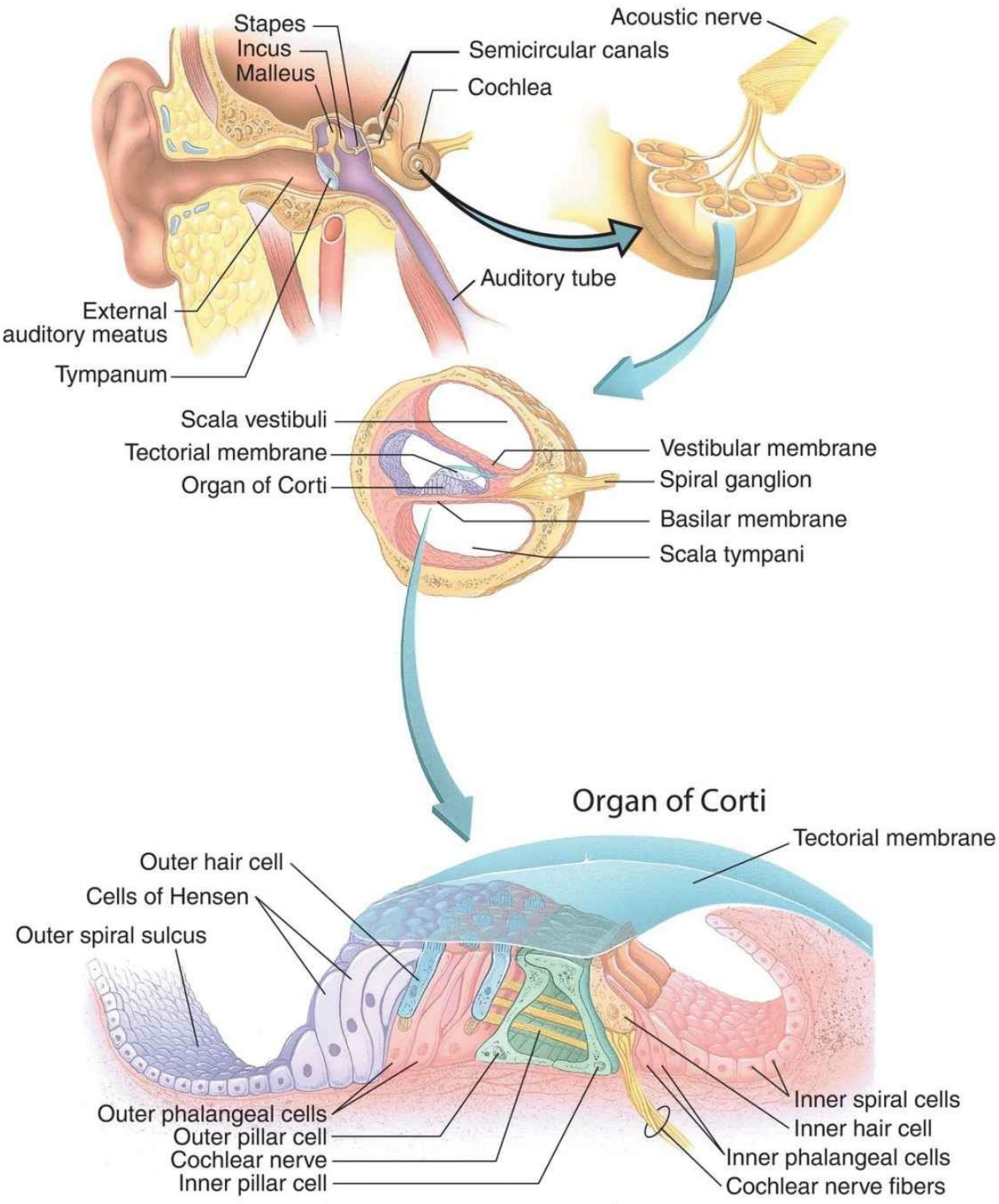
Stapes
Incus
Malleus
Semicircular canals
Cochlea
Acoustic nerve
Auditory tube
External auditory meatus
Tympanum
Scala vestibuli
Tectorial membrane
Organ of Corti
Vestibular membrane
Spiral ganglion
Basilar membrane
Scala tympani
Organ of Corti
Tectorial membrane
Outer hair cell
Cells of Hensen
Outer spiral sulcus
Outer phalangeal cells
Outer pillar cell
Cochlear nerve
Inner pillar cell
Inner spiral cells
Inner hair cell
Inner phalangeal cells
Cochlear nerve fibers

KEY

BC	bony cochlea	**OC**	spiral organ of Corti	**SV**	scala vestibuli
BM	basilar membrane	**OL**	osseous spiral lamina	**Sv**	stria vascularis
CD	cochlear duct	**SG**	spiral ganglion	**TM**	tectorial membrane
CNF	cochlear nerve fibers	**SL**	spiral ligament	**VM**	vestibular membrane
Ep	epithelium	**SP**	spiral prominence		
LS	limbus spiralis	**ST**	scala tympani		

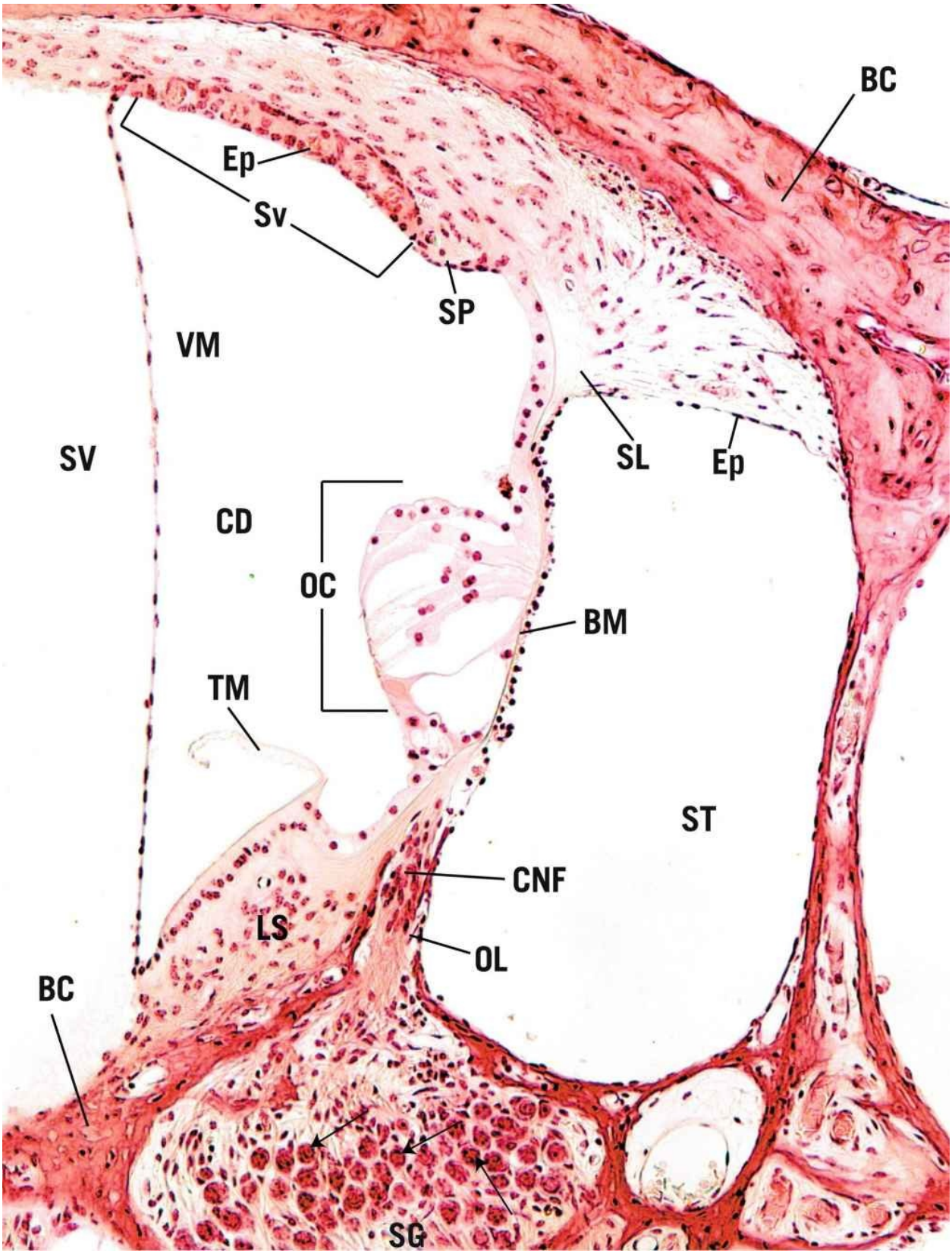

FIGURE 1

PLATE 19-6 Spiral Organ of Corti

FIGURE 1 Spiral organ of Corti (montage). Paraffin section. ×540.

The spiral organ of Corti lies on the **basilar membrane** (BM), whose two regions, the **zona pectinata** (ZP) and the **zona arcuata** (ZA), are delineated by the base of the **outer pillar cells** (OPC). The basilar membrane extends from the **spiral ligament** (SL) to the **tympanic lip** (TL) of the limbus spiralis. The **tectorial membrane** (TM) is anchored to the **vestibular lip** (VL) of the limbus spiralis. The tectorial membrane forms a roof over the **internal spiral sulcus** (IS). Observe the **cochlear nerve fibers** (CNF) traversing the tunnels of the **osseous spiral lamina** (OL). The lateral wall of the internal spiral sulcus is formed by the single row of **inner hair cells** (IH), flanked by the **inner phalangeal cells** (IPh) and **border cells** (Bc). The floor of the internal spiral sulcus is formed by **inner sulcus cells** (IC). Proceeding laterally, the **inner pillar cell** (IPC) and **outer pillar cell** (OPC) form the **inner tunnel of Corti** (ITC). The **spaces of Nuel** (SN) separate the three rows of **outer hair cells** (OH) from each other and from the outer pillar cells. Fine **nerve fibers** (NF) and **phalangeal processes** (PP) traverse these spaces. The outer hair cells are supported by **outer phalangeal cells** (OPh). The space between the **cells of Hensen** (CH) and the outermost row of outer phalangeal cells is the **outer tunnel** (OT). Lateral to the cells of Hensen are the darker staining, deeper positioned **cells of Boettcher** (CB) and the lighter staining, larger **cells of Claudius** (CC), which enclose the **outer spiral sulcus** (OSS). Note that the space above the spiral organ of Corti is the **cochlear duct** (CD), whereas the space below the basilar membrane is the scala tympani.

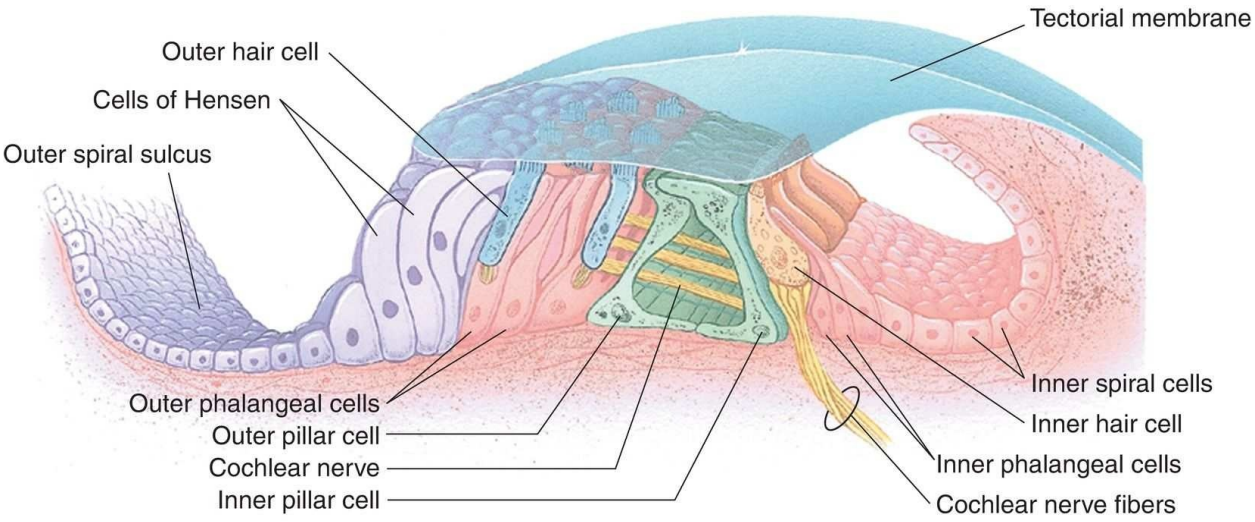

Organ of Corti

KEY

Bc	border cells	**IPh**	inner phalangeal cells	**PP**	phalangeal processes
BM	basilar membrane	**IS**	internal spiral sulcus	**SL**	spiral ligament
CB	cells of Boettcher	**ITC**	inner tunnel of Corti	**SN**	spaces of Nuel
CC	cells of Claudius	**NF**	nerve fibers	**TL**	tympanic lip
CD	cochlear duct	**OH**	outer hair cells	**TM**	tectorial membrane
CH	cells of Hensen	**OL**	osseous spiral lamina	**VL**	vestibular lip
CNF	cochlear nerve fibers	**OPC**	outer pillar cells	**ZA**	zona arcuata
IC	inner sulcus cells	**OPh**	outer phalangeal cells	**ZP**	zona pectinata
IH	inner hair cells	**OSS**	outer spiral sulcus		
IPC	inner pillar cells	**OT**	outer tunnel		

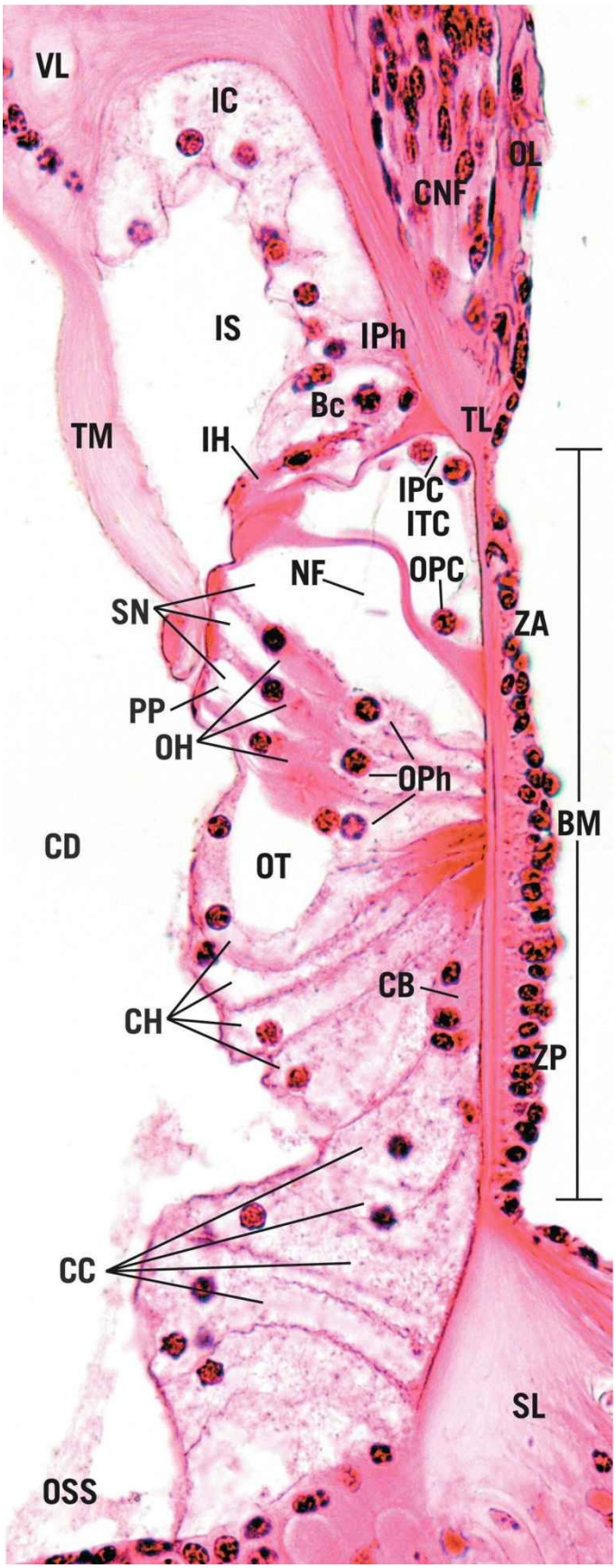
VL
IC
OL
CNF
IS
IPh
Bc
TL
TM
IH
IPC
ITC
NF
OPC
SN
ZA
PP
OH
OPh
BM
CD
OT
CB
CH
ZP
CC
SL
OSS

FIGURE 1

Selected Review of Histologic Images

REVIEW PLATE 19-1

FIGURE 1 Retina. Monkey. Paraffin section. ×540.

The **choroid layer** (Ch) of the eyeball is sandwiched between the sclera and the outermost layer, the **pigment epithelium** (1) of the retina. The **lamina of rods and cones** (2), the **external limiting membrane** (3), the **outer nuclear layer** (4), and the **outer plexiform layer** (5) compose the various layers of the rods and cones. The **inner nuclear layer** (6) houses the nuclear regions of the horizontal, amacrine, bipolar, and Müller cells.

FIGURE 2 Retina. Monkey. Paraffin section. ×540.

This photomicrograph is similar to the previous figure but it includes the entire thickness of the retina. The **pigment epithelium** (1) abuts the **lamina of rods and cones** (2). The **external limiting membrane** (3), the **outer nuclear layer** (4), and the **outer plexiform layer** (5), as well as the lamina of rods and cones (2), compose the various layers of the rods and cones. The **inner nuclear layer** (6) houses the nuclear regions of the horizontal, amacrine, bipolar, and Müller cells. Synapses among the axons and dendrites of amacrine, ganglion, and bipolar cells occur in the **inner plexiform layer** (7). Observe the **ganglion cells layer** (8), the **optic nerve fiber layer** (9), and the **inner limiting membrane** (*arrow*) that constitute the innermost three layers of the retina.

FIGURE 3 Eyelid. Human. Paraffin section. ×132.

This photomicrograph is a higher magnification of the region of the tarsal gland near the free edge (margin) of the eyelid. The **duct of the tarsal gland** (TGd) receives meibum, the lipid-rich secretion, from the lobes of the **tarsal gland** (TG), also known as Meibomian glands, and delivers it to the free edge of the eyelids. The **palpebral conjunctiva** (pC) is a stratified columnar to low columnar epithelium interspersed with goblet cells.

FIGURE 4 Eyelid. Human. Paraffin section. ×132.

This photomicrograph is a higher magnification of the skin aspect near the margin of the eyelid. Note that the interface of the **epidermis** (Ep) and **dermis** (D) is relatively smooth, displaying a virtual absence of a rete apparatus. Observe that the dermis is well supplied by **blood vessels** (BV), and the presence of **eyelashes** (EL) is also evident. The **orbicularis oculi muscle** (OOM) of the eyelid is composed of skeletal muscle.

KEY

1	pigment epithelium	**6**	inner nuclear layer	**EL**	eyelash
2	lamina of rods and cones	**7**	inner plexiform layer	**Ep**	epidermis
3	external limiting membrane	**8**	ganglion cell layer	**OOM**	orbicularis oculi muscle
4	outer nuclear layer	**9**	optic nerve fiber layer	**pC**	palpebral conjunctiva
5	outer plexiform layer	**BV**	blood vessel	**TG**	tarsal gland
		Ch	choroid layer	**TGd**	duct of the tarsal gland
		D	dermis		

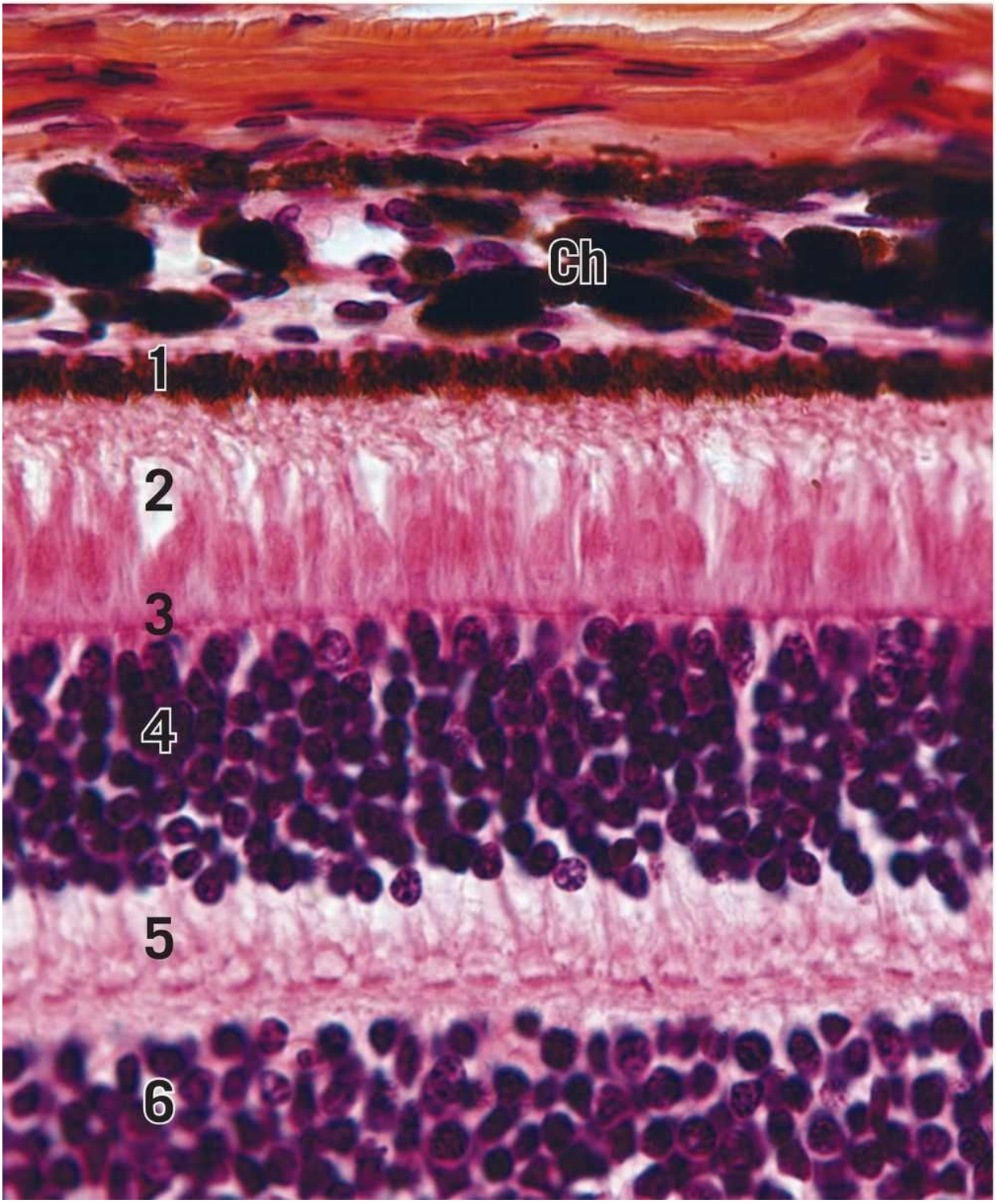

FIGURE 1

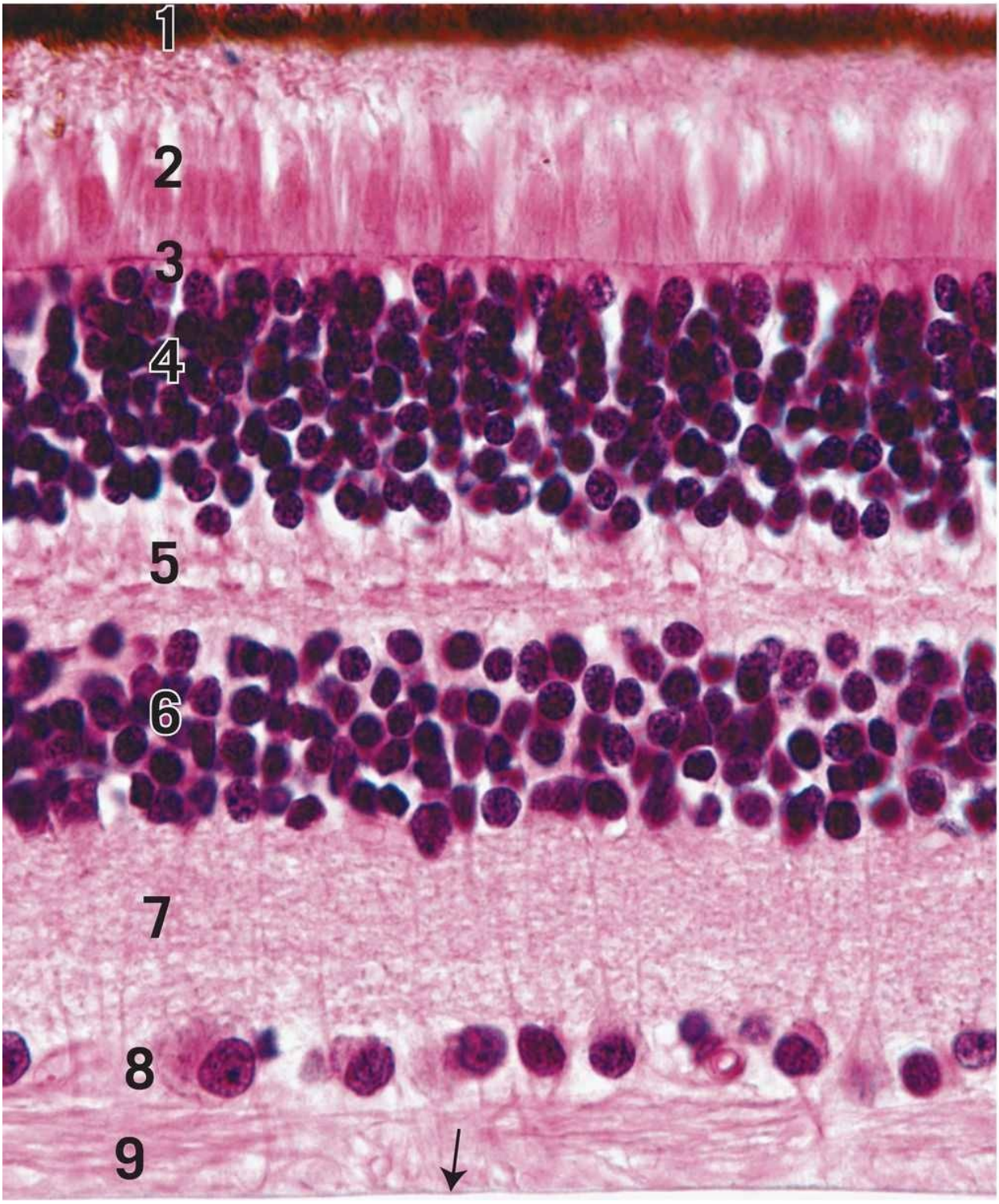

FIGURE 2

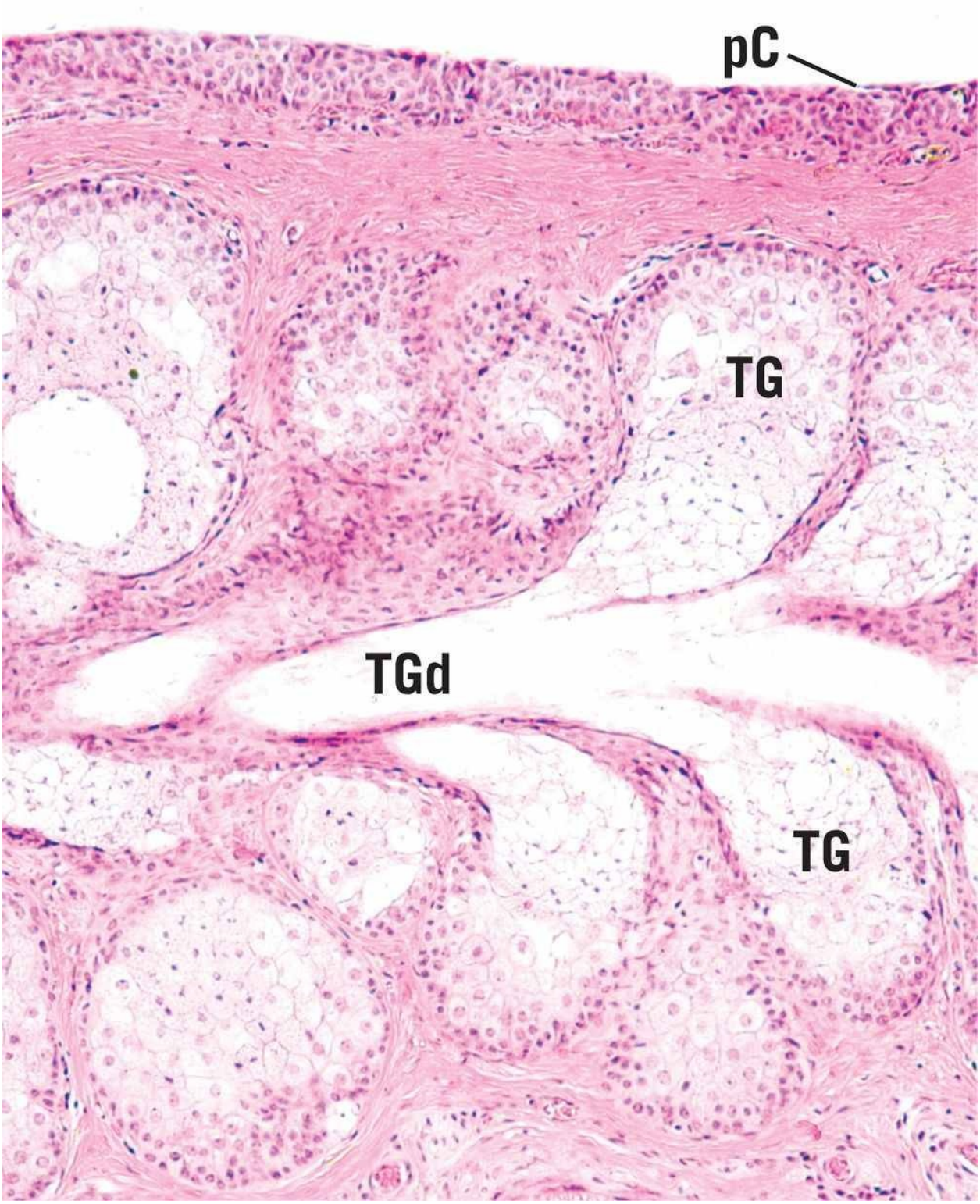

FIGURE 3

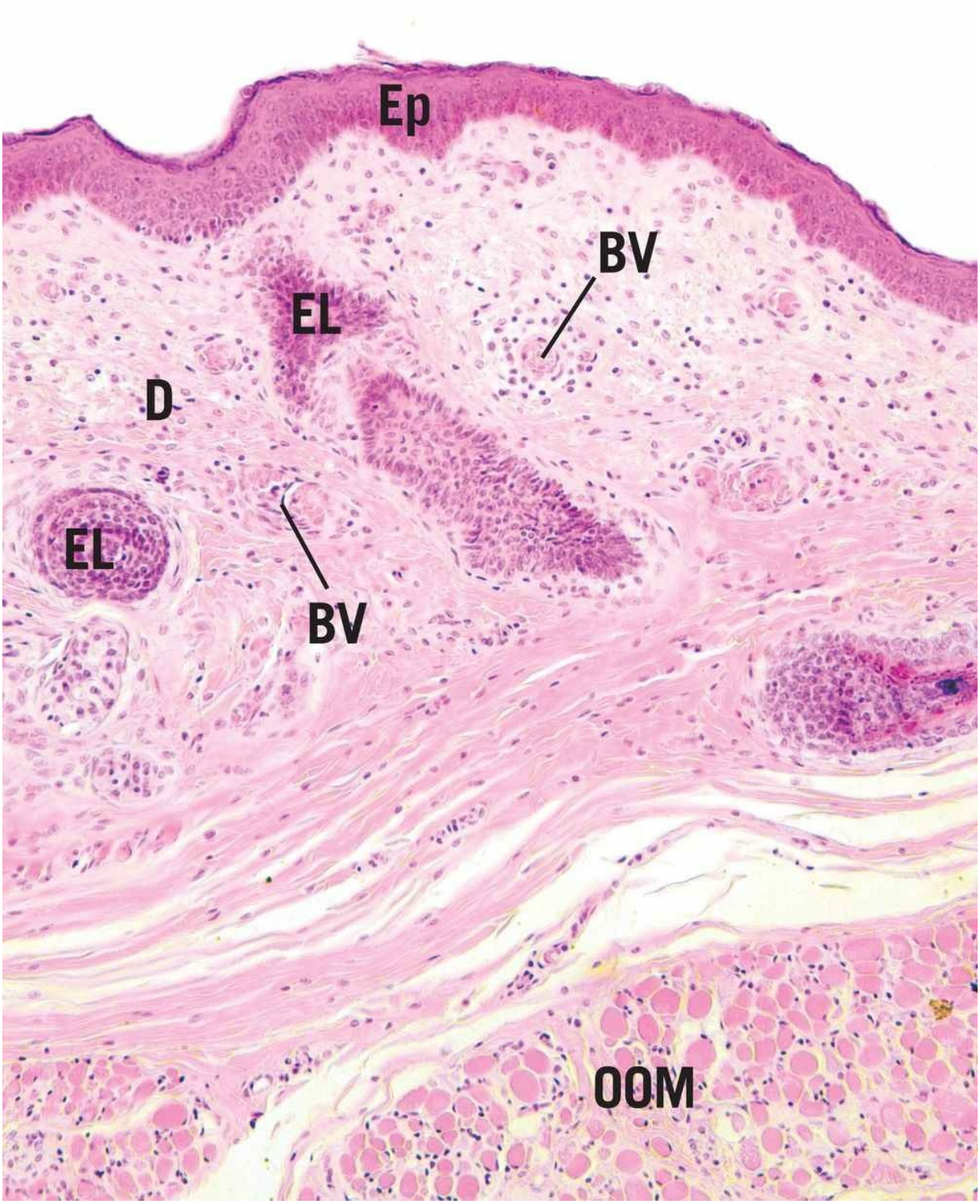

FIGURE 4

Summary of Histological Organization

I. EYE

A. Fibrous Tunic

1. Cornea

The **cornea** is composed of six layers. From superficial to deep, they are

a. *Stratified Squamous Nonkeratinized Epithelium*

b. *Bowman's Membrane*
The outer, homogeneous layer of the stroma.

c. *Stroma*
A transparent, dense, regular, collagenous connective tissue housing **fibroblasts** and occasional **lymphoid cells**, constituting the bulk of the cornea.

d. *Dua layer*
A thin, collagenous membrane that provides protection for the cornea.

e. *Descemet's Membrane*
A thick, basal lamina.

f. *Corneal Endothelium*
Not a true endothelium, a simple **squamous-to-cuboidal epithelium**.

2. Sclera

The **sclera**, the white of the eye, is composed of three layers: the outer **episcleral tissue** housing blood vessels; the middle **stroma**, composed of dense, regular, collagenous connective tissue; and the **suprachoroid lamina**, a loose connective tissue housing **fibroblasts** and **melanocytes**.

B. Vascular Tunic

The **vascular tunic** (**uvea**) is a pigmented, vascular layer housing smooth muscles. It is composed of the **choroid membrane**, the **ciliary body**, and the **iris**.

1. Choroid Membrane

The **choroid membrane** is composed of four layers. The **suprachoroid layer** is shared with the sclera and houses **fibroblasts** and **melanocytes**. The **vascular** and **choriocapillary layers** house larger vessels and capillaries, respectively. The **glassy membrane** (of Bruch), interposed between the choroid and the retina, is composed of basal lamina, collagen, and elastic fibers.

2. Ciliary Body

The **ciliary body** is the region of the vascular tunic located between the **ora serrata** and the iris. The ciliary body is composed of the numerous, radially arranged, **aqueous humor–forming ciliary processes** that together compose the **ciliary crown** from which **suspensory ligaments** extend to the lens. Three layers of **smooth muscle**, oriented more or less meridianally, radially, and circularly, function in visual accommodation. The **vascular layer** and **glassy membrane** of the choroid continue into the ciliary body. The inner aspect of the ciliary body is covered by the inner nonpigmented and outer pigmented layers of the **ciliary epithelium**.

3. Iris

The **iris**, separating the **anterior** from the **posterior chamber**, is attached to the ciliary body along its outer circumference. The free edge of the iris forms the **pupil** of the eye. The iris is composed of three layers: the outer (frequently incomplete) **simple squamous epithelial layer**, a continuation of the corneal epithelium; the intermediate **fibrous layer**, composed of the nonvascular **anterior stromal** and vascular **general stromal layers** that house numerous **melanocytes** and **fibroblasts**; and the posterior **pigmented epithelium**. The **sphincter** and **dilator muscles** of the pupil are composed of myoepithelial cells.

C. Retinal Tunic

The **retinal tunic**, the deepest of the three layers, consists of the **pars iridica**, **pars ciliaris**, and **pars optica**. The last of these is the only region of the retina that is sensitive to light, extending as far anteriorly as the **ora serrata**, where it is continuous with the pars ciliaris.

1. Pars Optica

The **pars optica** is composed of 10 layers.

a. Pigment Epithelium

The **pigment epithelium** is attached to the choroid membrane.

b. Lamina of Rods and Cones

The **outer** and **inner segments** of the photoreceptor cells form the first layer; the remainder of these cells constitutes the next three layers.

c. External Limiting Membrane

The **external limiting membrane** is not a true membrane. It is merely a junctional specialization between the photoreceptor cells and processes of **Müller** (supportive) **cells**.

d. Outer Nuclear Layer

The **outer nuclear layer** houses the cell bodies (and nuclei) of the photoreceptor cells. At the **fovea centralis**, only cones are present.

e. Outer Plexiform Layer

The **outer plexiform layer** is the region of synapse formation between the **axons** of photoreceptor cells and the processes of **bipolar** and **horizontal cells**.

f. Inner Nuclear Layer

The **inner nuclear layer** houses the **cell bodies of Müller**, **amacrine** (associative), **bipolar**, and **horizontal cells**.

g. Inner Plexiform Layer

The **inner plexiform layer** is the region of synapses between **dendrites** of **ganglia cells** and **axons** of **bipolar cells**. Moreover, processes of **Müller** and **amacrine cells** are also present in this layer.

h. Ganglion Cell Layer

The **ganglion cell layer** houses the **cell bodies** of **multipolar neurons**, which are the final link in the neuronal chain of the retina, and their **axons** form the optic nerve. Additionally, **neuroglia** are also located in this layer.

i. Optic Nerve Fiber Layer

The **optic nerve fiber layer** is composed of the **unmyelinated axons** of the **ganglion cells**, which are collected as the optic nerve.

j. Inner Limiting Membrane

The **inner limiting membrane** is composed of the expanded terminal processes of **Müller cells**.

2. Pars Ciliaris and Pars Iridica Retinae

At the **pars ciliaris** and **pars iridica retinae**, the retinal layer has been reduced to a thin epithelial layer consisting of a columnar and a pigmented layer lining the ciliary body and iris.

D. Lens

The **lens** is a biconvex, flexible, transparent disc that focuses the incident rays of light on the retina. It is composed of three layers, an elastic **capsule** (basement membrane), an anteriorly placed **simple cuboidal epithelium**, and **lens fibers**, modified epithelial cells derived from the **equator** of the lens.

E. Lacrimal Gland

The **lacrimal gland** is external to the eye, located in the superolateral aspect of the orbit. It is a **compound tubuloacinar gland**, producing a lysozyme-rich serous fluid with a slightly alkaline pH.

F. Eyelid

The **eyelid** is covered by **thin skin** on its external aspect and by **conjunctiva**, a mucous membrane, on its inner aspect. A thick, dense, fibrous connective tissue **tarsal plate** maintains and reinforces the eyelid. Associated with the tarsal plate are the **tarsal glands**, secreting an oily sebum that is delivered to the margin of the eyelid. Muscles controlling the eyelid are located within its substance. Associated with the eyelashes are **sebaceous glands**. Ciliary glands are located between eyelashes.

II. EAR

A. EXTERNAL EAR

1. Auricle

The **auricle** is covered by thin skin and is supported by highly flexible **elastic cartilage plate**.

2. External Auditory Meatus

The **external auditory meatus** is a **cartilaginous tube** lined by skin, containing **ceruminous glands** and some fine **hair**. The skin of the external meatus is continuous with the external covering of the tympanic membrane. In the medial aspect of the meatus, the cartilage is replaced by **bone**.

3. Tympanic Membrane

The **tympanic membrane** is a thin, taut membrane separating the external from the middle ear. It is lined by **stratified squamous keratinized epithelium**

externally and low **cuboidal epithelium** internally and possesses a core of **collagen fibers** disposed in two layers.

B. Middle Ear

The **middle ear** is composed of the **simple cuboidal epithelium**–lined **tympanic cavity** containing the three **ossicles** (**malleus**, **incus**, and **stapes**). The tympanic cavity communicates with the nasopharynx via the cartilaginous and bony **auditory tube**. The medial wall of the middle ear communicates with the inner ear via the **oval** (**vestibular**) and **round** (**cochlear**) **windows**.

C. Inner Ear

1. Cochlea

The bony **cochlea** houses the endolymph-filled **cochlear duct** that subdivides the perilymph-filled cochlea into the superiorly positioned **scala vestibuli** and the inferiorly located **scala tympani**.

a. *Cochlear Duct*

The **cochlear duct** houses the **spiral organ of Corti** that lies on the **basilar membrane**. The spiral organ of Corti is composed of **cells of Claudius**, **cells of Boettcher**, and **cells of Hensen**, all of which assist in the formation of the **outer tunnel** along with the **outer hair cells** and **outer phalangeal cells**. The **tectorial membrane** lies over the outer hair cells as well as the **inner hair cells**, thus forming the **internal spiral tunnel**. The region between the inner and outer hair cells is occupied by **pillar cells**, which assist in the formation of the **inner tunnel** (**of Corti**). The **stria vascularis** constitutes the outer wall of the cochlear duct. Nerve fibers lead to the **spiral ganglion** (housing pseudounipolar cells) in the **modiolus**.

b. *Membranous Labyrinth*

The **membranous labyrinth** is composed of the **utricle**, the **saccule**, and the three **semicircular canals**.

2. Utricle and Saccule

The **utricle** and **saccule** are both filled with **endolymph** and house **maculae**. Each **macula** is composed of simple **columnar epithelium** composed of two cell types, neuroepithelial **hair cells** and **supporting cells**. The free surface of the macula displays the **otolithic membrane**, housing small particles called **otoliths**.

3. Semicircular Canals

The three **semicircular canals** are oriented perpendicular to each other. The **ampulla** of each canal houses a **crista**, a structure similar to a macula, composed of neuroepithelial **hair cells** and **supporting cells**. A gelatinous **cupula** is located at the free surface of the crista, but it contains no otoliths.

CHAPTER 20

HISTOLOGICAL TECHNIQUES

The modern scope of histology is the study of cells, tissues, and organs of the body by the use of magnifying techniques that involve the use of various types of microscopy. The only available technique up to the mid-1900s was the use of optical microscopy that used natural or electrically produced light as the illumination source, but in the 1950s, transmission electron microscopy (TEM) was invented that used electrons as a light source. Somewhat later, scanning electron microscopy (SEM) was invented as well as other forms of illumination that allowed visualization of the structures and even of the functions of cells, organs, and organ systems. Since an Atlas of Histology presents images procured mostly by light microscopy, TEM, and SEM, only these techniques are described.

Light Microscopy

The light microscopic study of cells, tissues, and organs requires that the material to be examined be sectioned thinly enough to permit light or electrons to penetrate it and that the light be sufficient to be collected by the lenses of the microscope and to reach the retina of the examiner. Moreover, the tissue has to maintain its natural, living characteristics; otherwise the viewer will have a distorted picture of the tissue. Over the years, numerous procedures were developed and refined to make sure that there is a close resemblance between the image under the microscope and the properties of the tissue while it was in its living state. These procedures include fixation, dehydration, clearing, embedding, sectioning, mounting, staining, and the affixing of a coverslip over the section.

- **Fixation** is the use of chemicals that inhibits tissue necrolysis and prevents alteration of its normal morphology. For light microscopy, the fixative of

choice is neutral buffered formalin, although many other fixatives are commonly used.

- **Dehydration** and **clearing** are accomplished by using an increasing concentration of ethanol (from 50% to 100%) followed by a clearing agent such as xylene to make the tissue transparent and miscible with an embedding material.
- **Embedding** and **sectioning** is the process that permeates the tissue with an agent, such as **paraffin** or a **plastic polymer**, that can be sliced into sections thin enough to be transparent to visible light. Tissues embedded in paraffin are usually sectioned 5 to 10 ⋆m in thickness, whereas those embedded in plastic are sectioned much thinner (0.1 ⋆m or less). Many other embedding media and sectioning techniques are also available.
- Sections obtained from paraffin or plastic blocks are **mounted** on glass slides coated with an adhesive material, such as albumin, to ensure that the sections adhere to the glass slides.
- **Staining** of the sections is necessary because the optical densities of the various tissue elements are so similar that they are not distinguishable from one another without being treated with various dyes. Because many of the stains used are water miscible, the sections must be deparaffinized and rehydrated before they can be stained.
- The stained sections have to be dehydrated once again to permit them to be made permanent by the placing and affixing of a **coverslip** over the tissue section.

Terminology of Staining for Light Microscopy

Frequently, when staining histological sections, a **principal stain** is used in conjunction with a **counterstain**, a contrasting color that stains those components of the tissue that are not stained well with the principal stain. Usually, the stains are either **acidic** (**anionic**) or **basic** (**cationic**) and are attracted to those components of the cell or tissue that are basic or acidic, respectively. Therefore, the acidic components of the cell, such as nucleic acids, attract the basic stains and are said to be **basophilic**. Those components of the cell whose pH is greater than pH 7, such as many cytoplasmic proteins, attract acidic stains, and are said to be **acidophilic**.

Common Stains Used in Histology

Although a great number of histologic and histopathologic stains have been developed, only the most commonly used stains are listed in this chapter (Figs. 20-1 to 20-14).

FIGURE 20-1 Hematoxylin and eosin

Hematoxylin, in conjunction with the counterstain eosin, is one of the most commonly used stains in histological and histopathological preparations. Hematoxylin is a basic stain, which dyes nuclei, nucleoli, and ribosomes blue to purple in color. Eosin stains basic components of the cell, including myofilaments of muscle, pink to light red in color. Red blood cells stain orange to bright red in color. Additionally, extracellular matrix proteins, such as collagen, are also stained pink to light red.

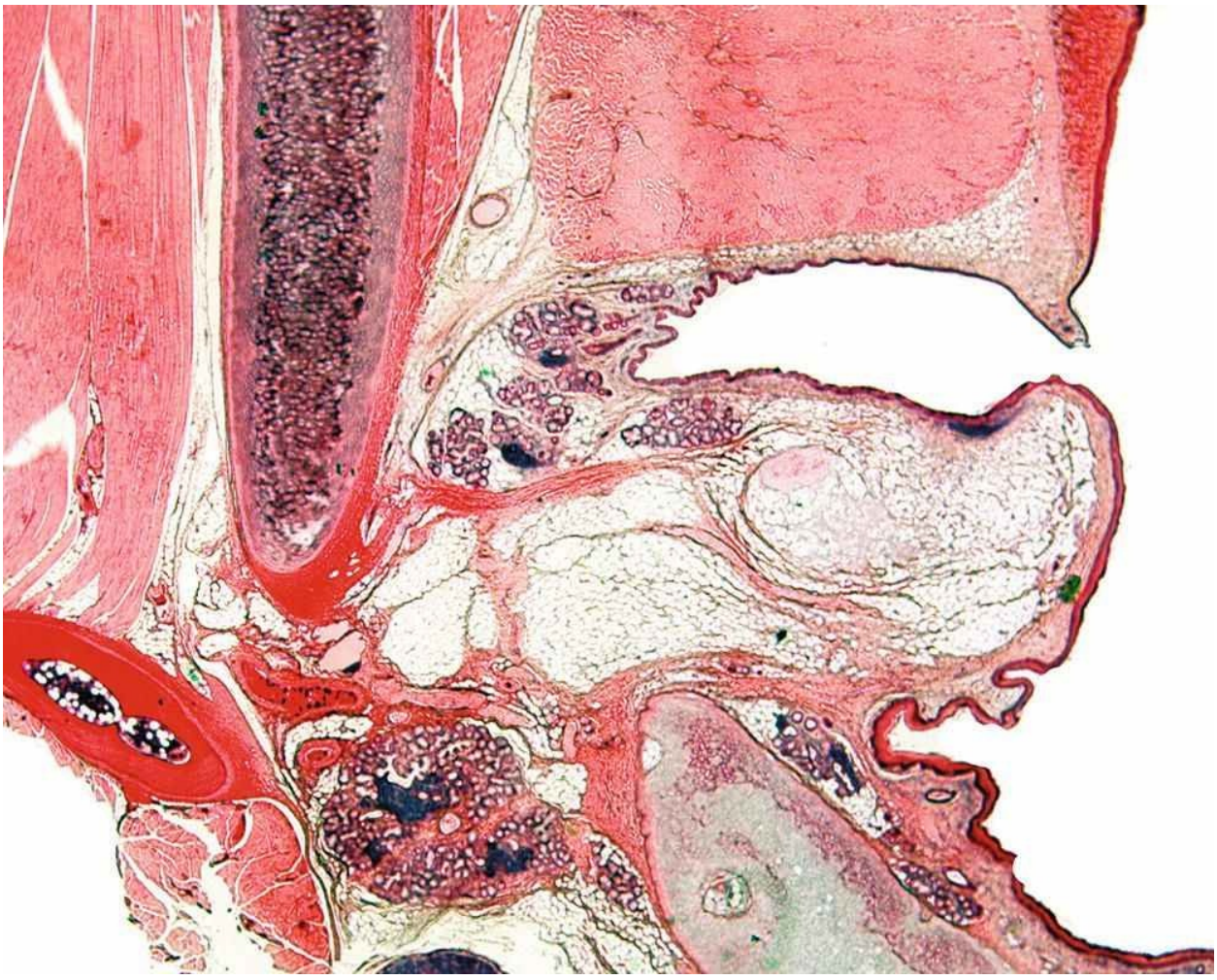

FIGURE 20-2 Wright's stain

Wright's stain and the related Giemsa's stain are designed specifically for staining cells of blood. It stains erythrocytes salmon pink; nuclei of leukocytes and granules of platelets stain dark blue to purple, whereas the specific granules of eosinophils stain salmon pink, and those of basophils stain dark blue to black. The cytoplasm of lymphocytes and monocytes stains a light blue in color.

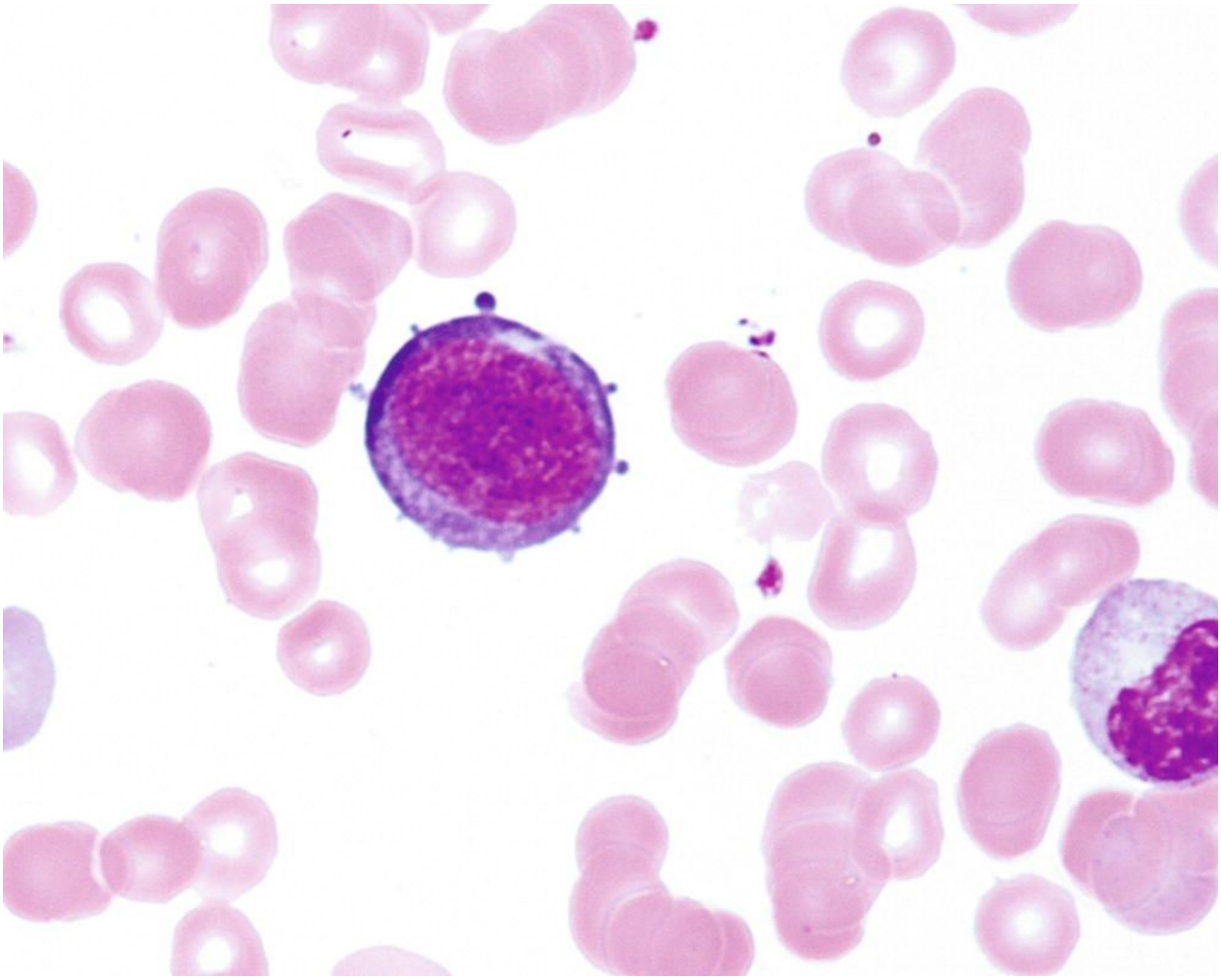

FIGURE 20-3 Weigert's method for elastic fibers and elastic van Gieson's stain

Weigert's method and Van Gieson's stain for elastic fibers are both used commonly to stain elastic fibers. They both dye elastic fibers dark blue to black.

Since nuclei also stain dark gray to black, the fibroblasts present among the elastic fibers are very difficult to see.

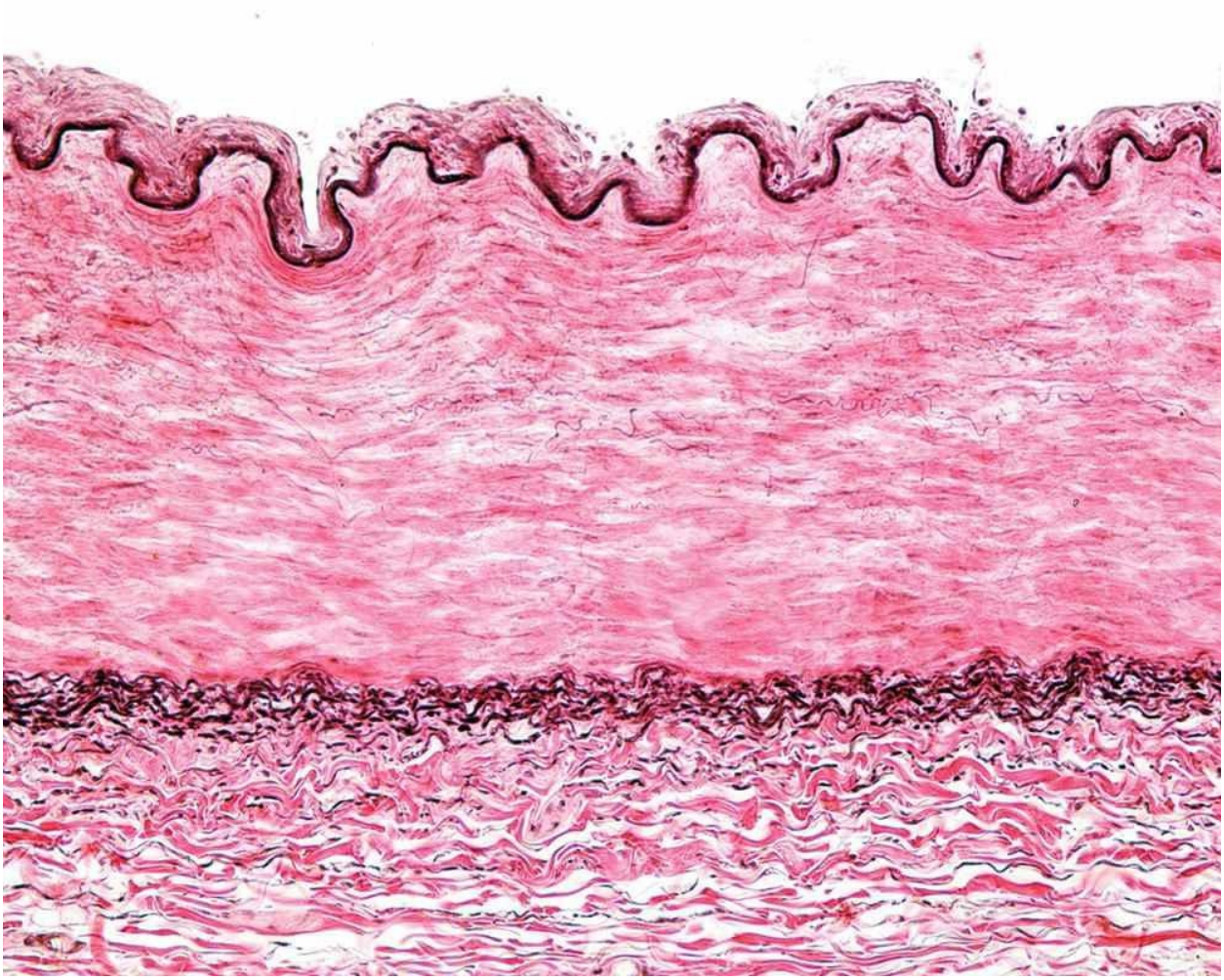

FIGURE 20-4 Silver stain

Silver stain uses silver salts in solution that precipitate out as silver metal on the surfaces of type III collagen fibers (reticular fibers), staining them black. Some cells, such as diffuse neuroepithelial cells (DNES cells), also stain with silver stains and were called argentaffin or argyrophilic cells. Their granules stain brown to black with silver stains.

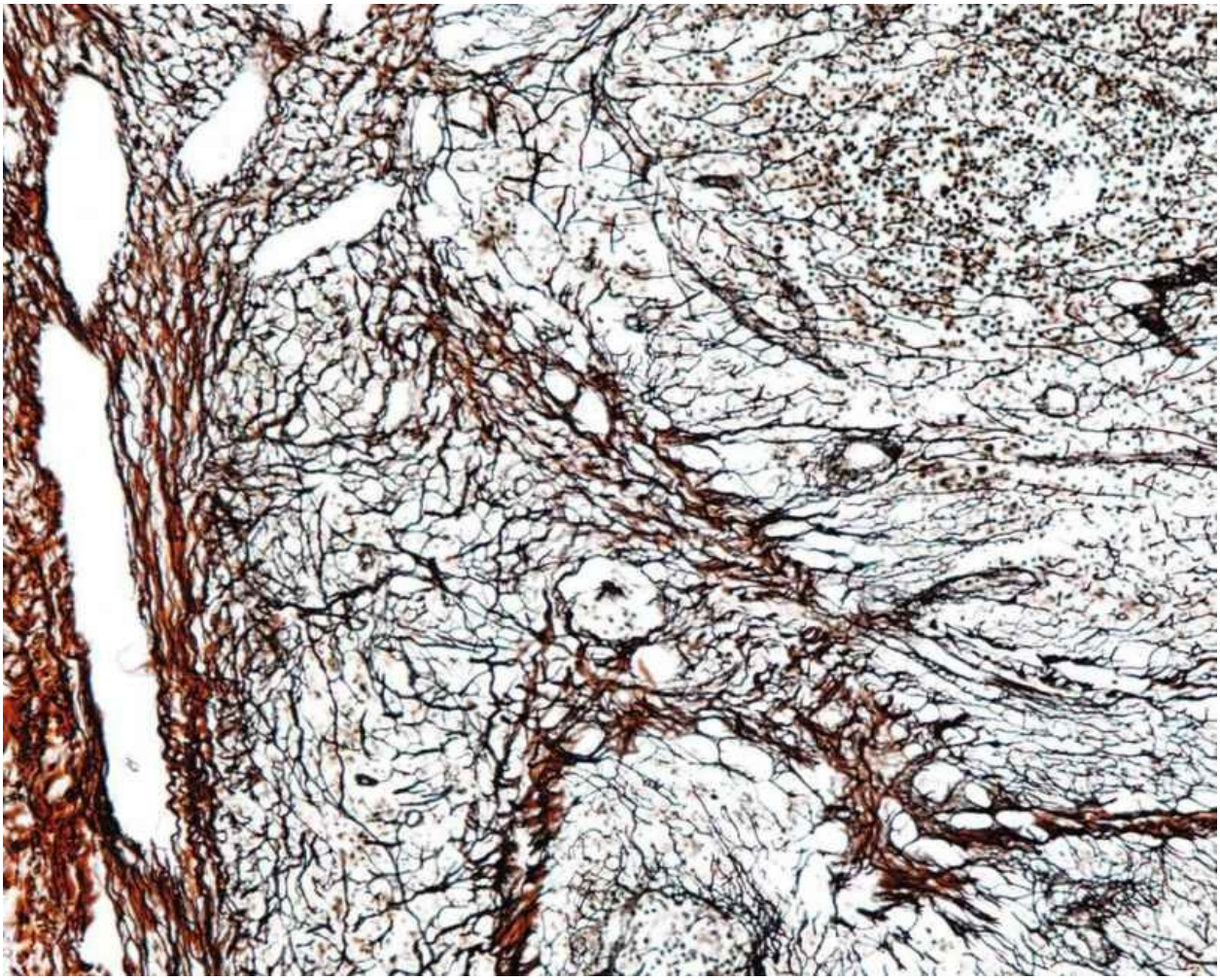

FIGURE 20-5 Iron hematoxylin

Iron ammonium sulfate is as a mordant (used to ensure strong adherence of the hematoxylin to the tissue) permitting very good visualization of cell membranes and membrane complexes, such as terminal bars, cross striations of skeletal and cardiac muscle, as well as intercalated discs of cardiac muscle.

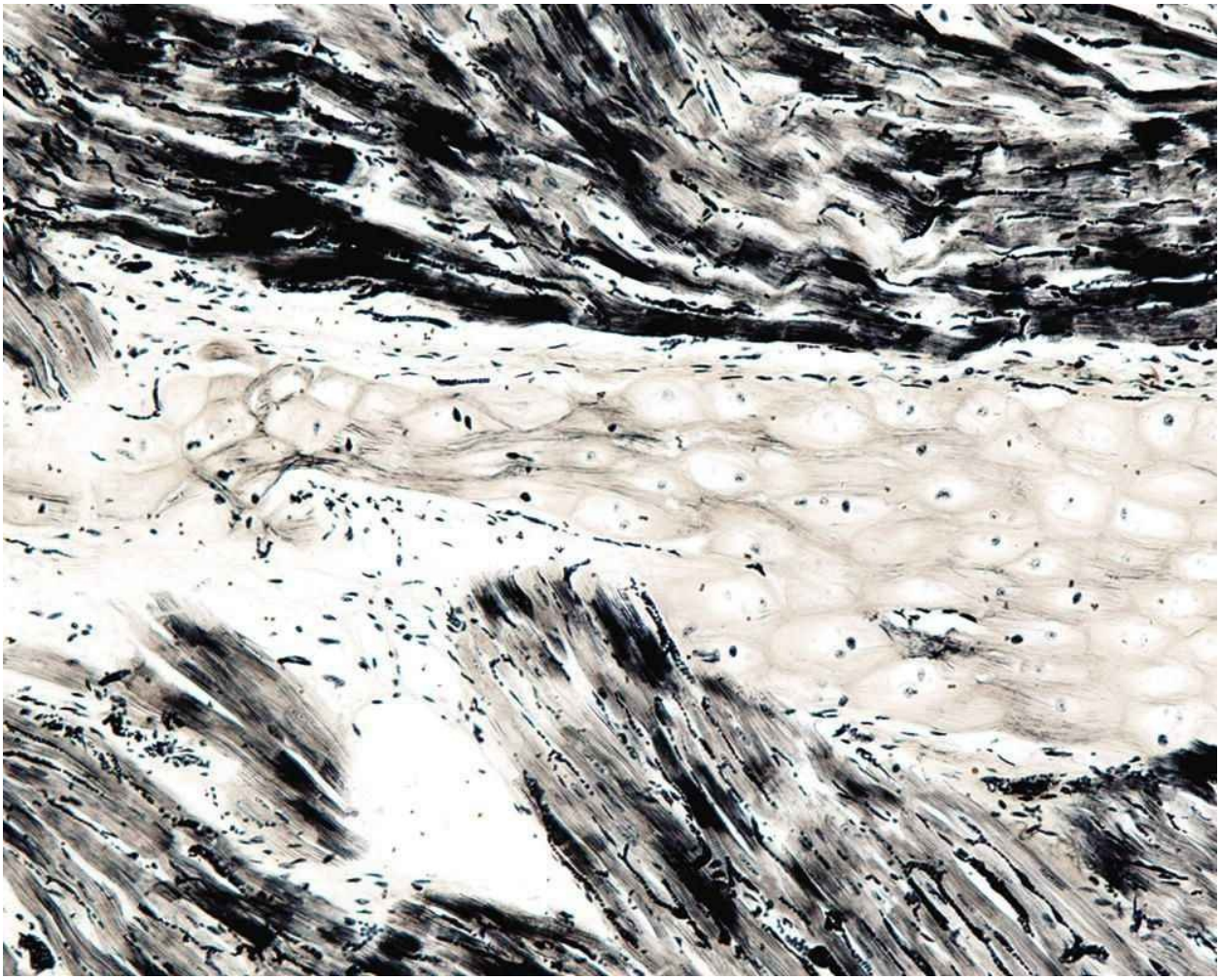

FIGURE 20-6 Bielschowsky's silver stain

Bielschowsky's stain uses silver salts to permeate the tissue, and then the silver is reduced so that it stains dendrites and axons black. The surrounding tissues are golden-brown-yellow with a tinge of red in the cytoplasm, and the nucleoli are black.

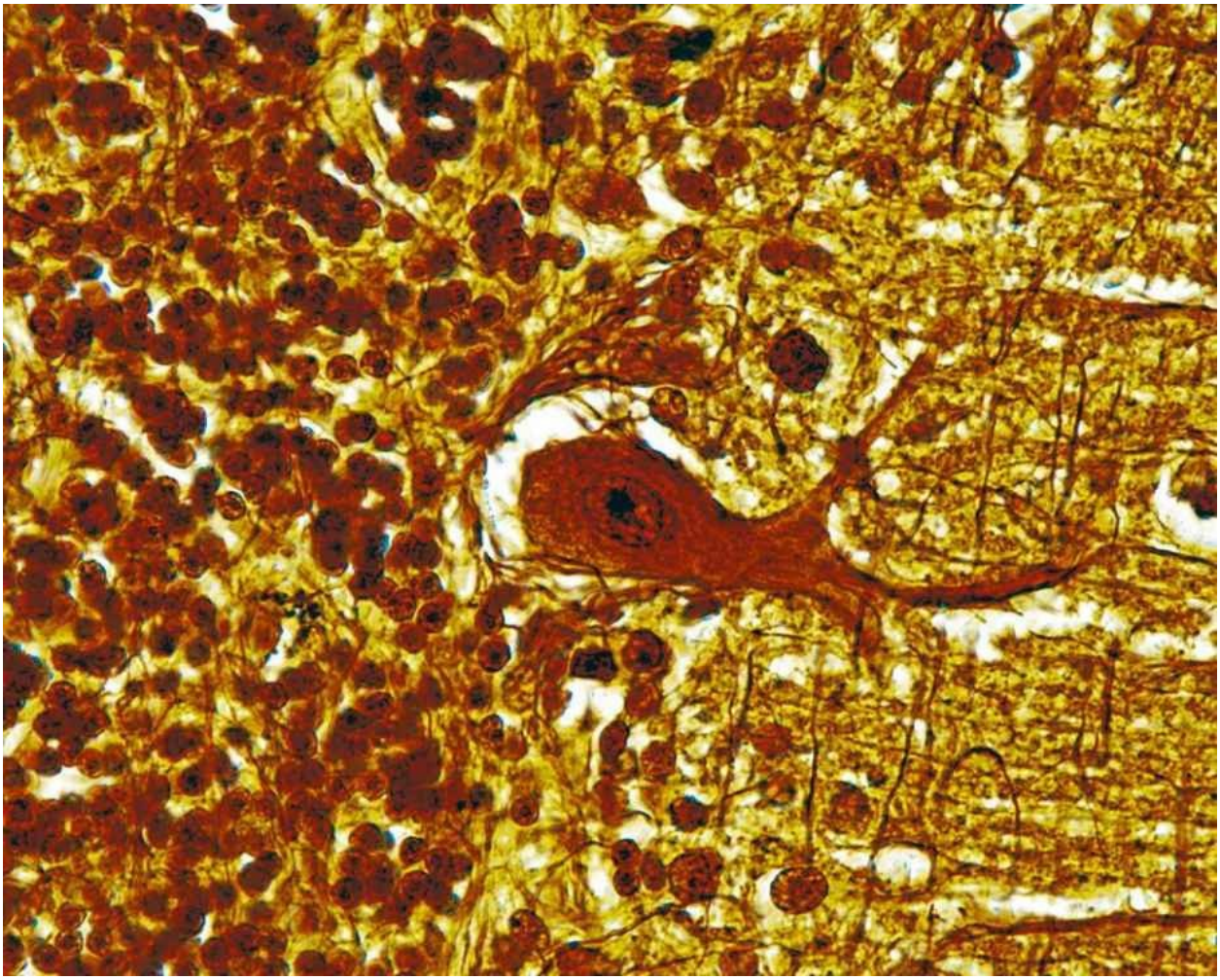

FIGURE 20-7 Masson's trichrome

As the name implies, this stain produces three colors and is used to differentiate collagen of connective tissues from muscle and other living cells. Depending on the variant used, collagen is stained blue or green, muscle cells are red, cytoplasm of nonmuscle cells are a pink to light red, and nuclei stain black. (Reprinted from Mills SE, et al., eds. Sternberg's Diagnostic Surgical Pathology, 6th ed. Philadelphia: Lippincott Williams & Wilkins, 2015. p. 1893, with permission.)

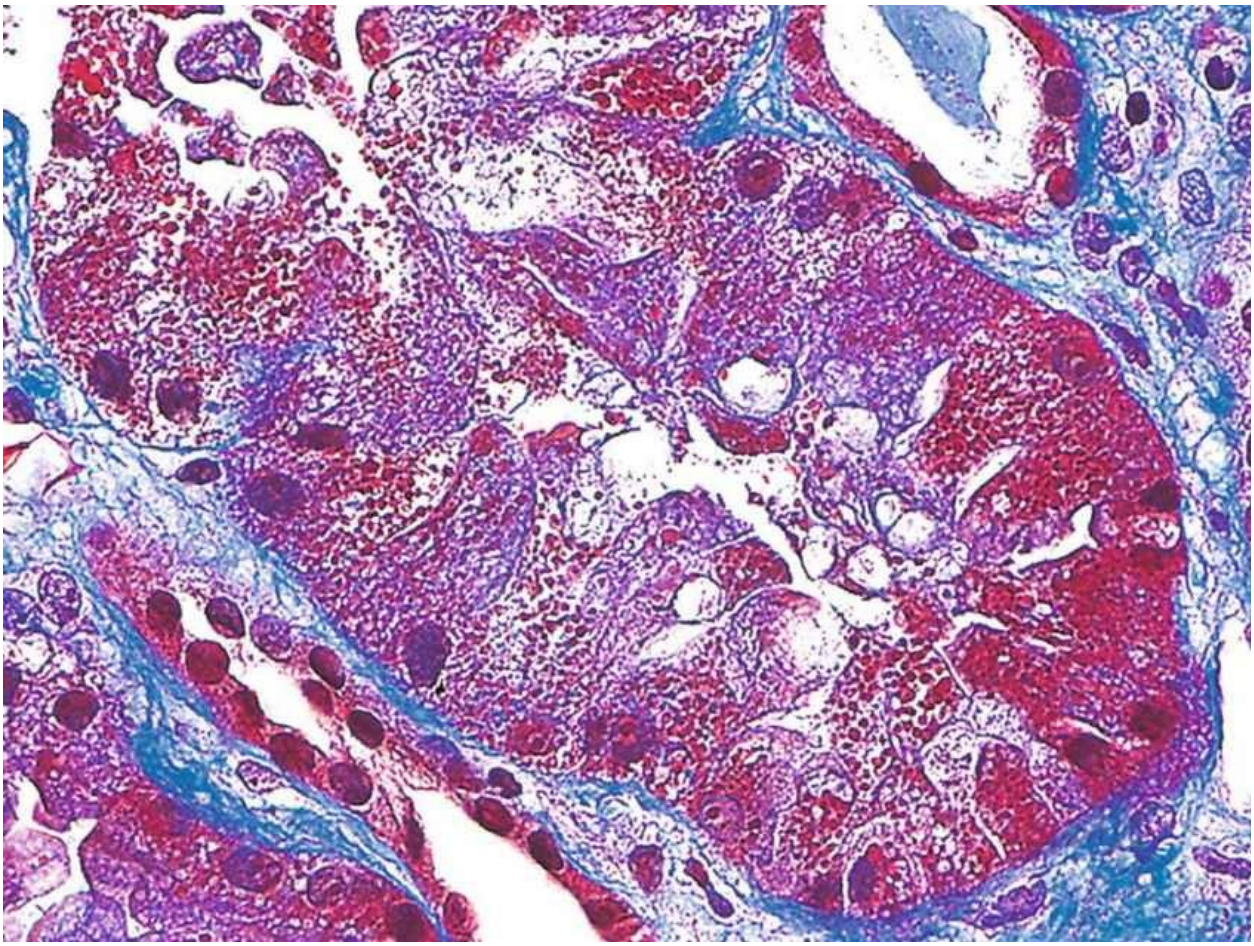

FIGURE 20-8 Periodic acid–Schiff reaction (PAS)

PAS reaction stains glycogens, glycoproteins, mucins, and glycolipids. Thus, basement membranes stain pinkish red, whereas mucins of goblet cells and of mucous salivary glands stain a deep red to magenta. (Reprinted from Mills SE, ed. Histology for Pathologists, 4th ed. Philadelphia: Lippincott Williams & Wilkins, 2012. p. 651, with permission.)

FIGURE 20-9 Alcian blue

Alcian blue is specific for staining mucins, glycoproteins, and the matrix of cartilage blue in color, whereas the cytoplasm stains a light pink and nuclei stain red. (Reprinted from Mills SE, ed. Histology for Pathologists, 4th ed. Philadelphia: Lippincott Williams & Wilkins, 2012. p. 445, with permission.)

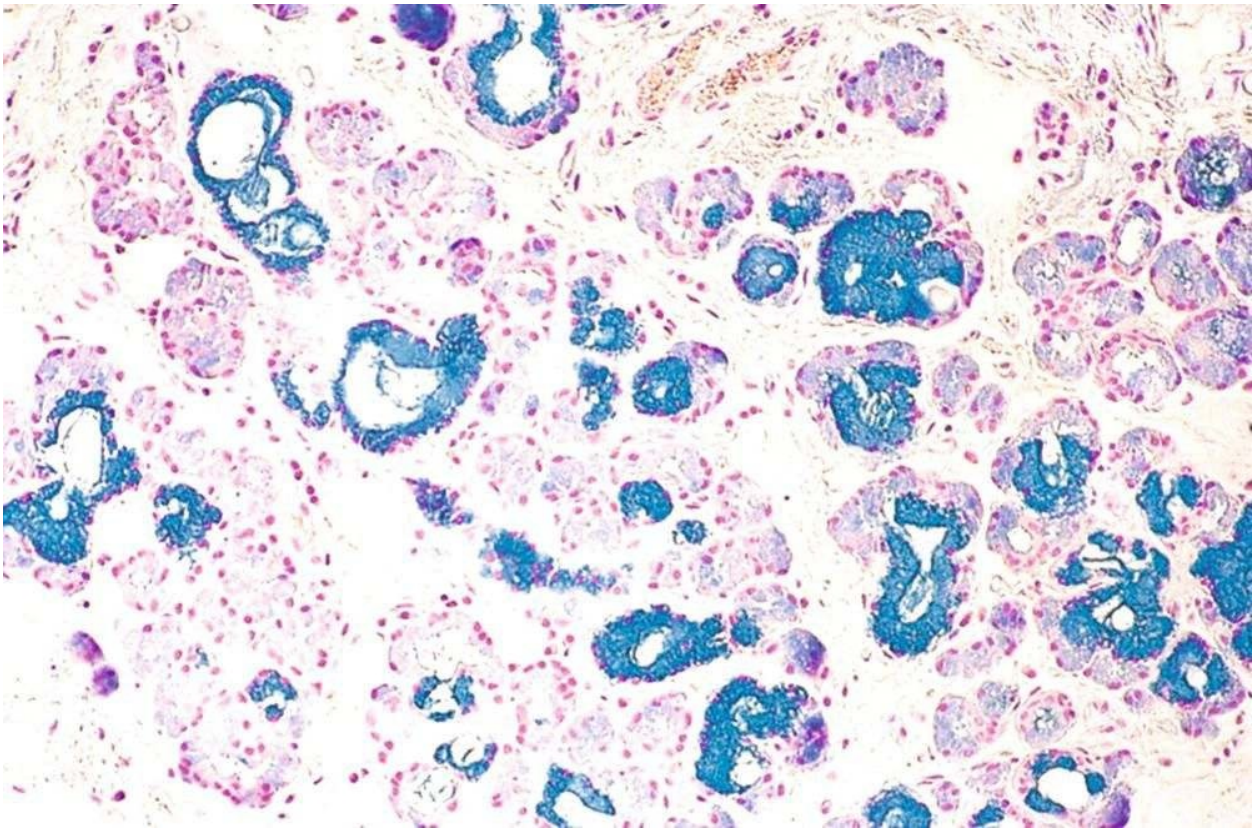

FIGURE 20-10 von Kossa stain

von Kossa stain uses silver salts that become reduced to demonstrate calcification and calcified tissues, which stain black. (Reprinted from Rubin E, Strayer DS, et al., eds. Rubin's Pathology. Clinicopathologic Foundations of Medicine, 7th ed. Baltimore: Lippincott Williams & Wilkins, 2014. p. 1334, with permission.)

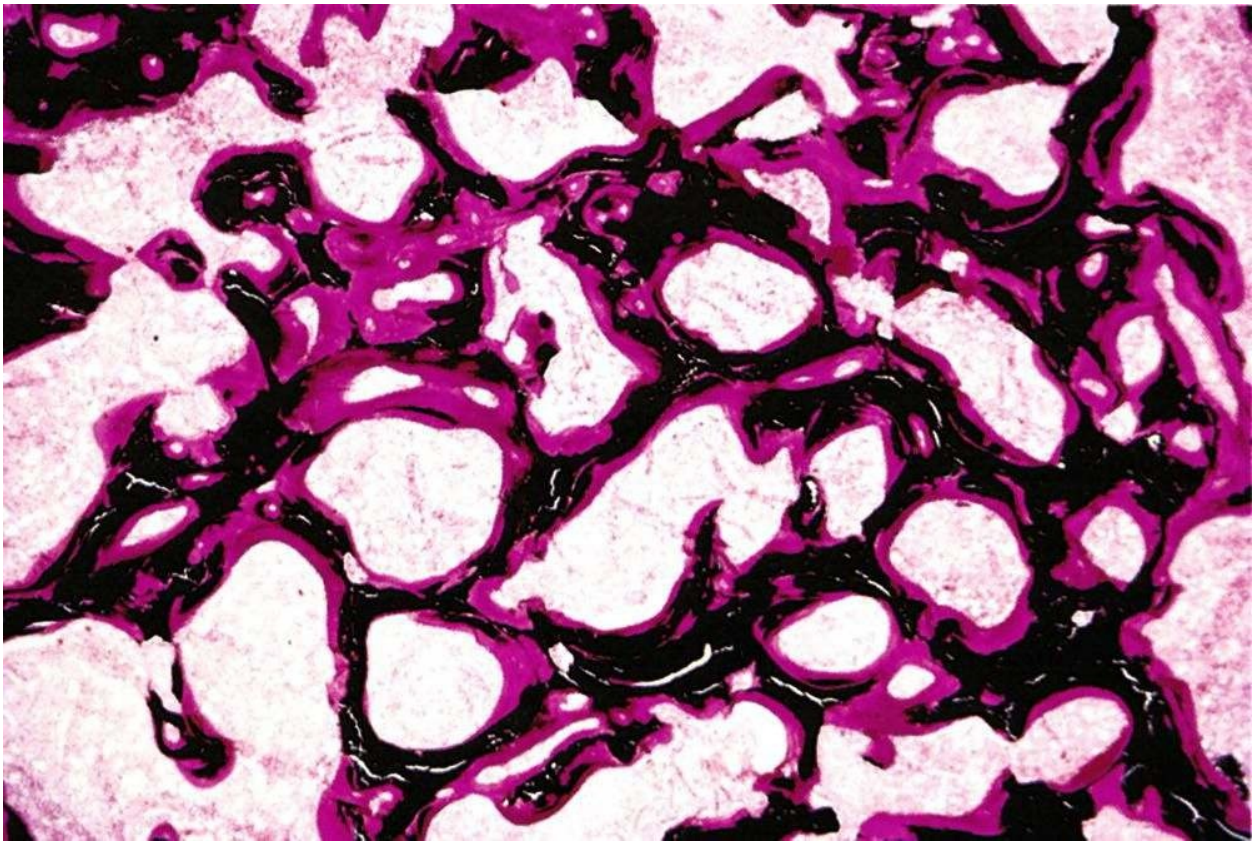

FIGURE 20-11 Sudan red

Sudan red is used to stain lipids, phospholipids, lipoproteins, and triglycerides, all of which stain an intense red with this dye. (Reprinted from Rubin E, Strayer DS, et al., eds. Rubin's Pathology. Clinicopathologic Foundations of Medicine, 7th ed. Baltimore: Lippincott Williams & Wilkins, 2014. p. 311, with permission.)

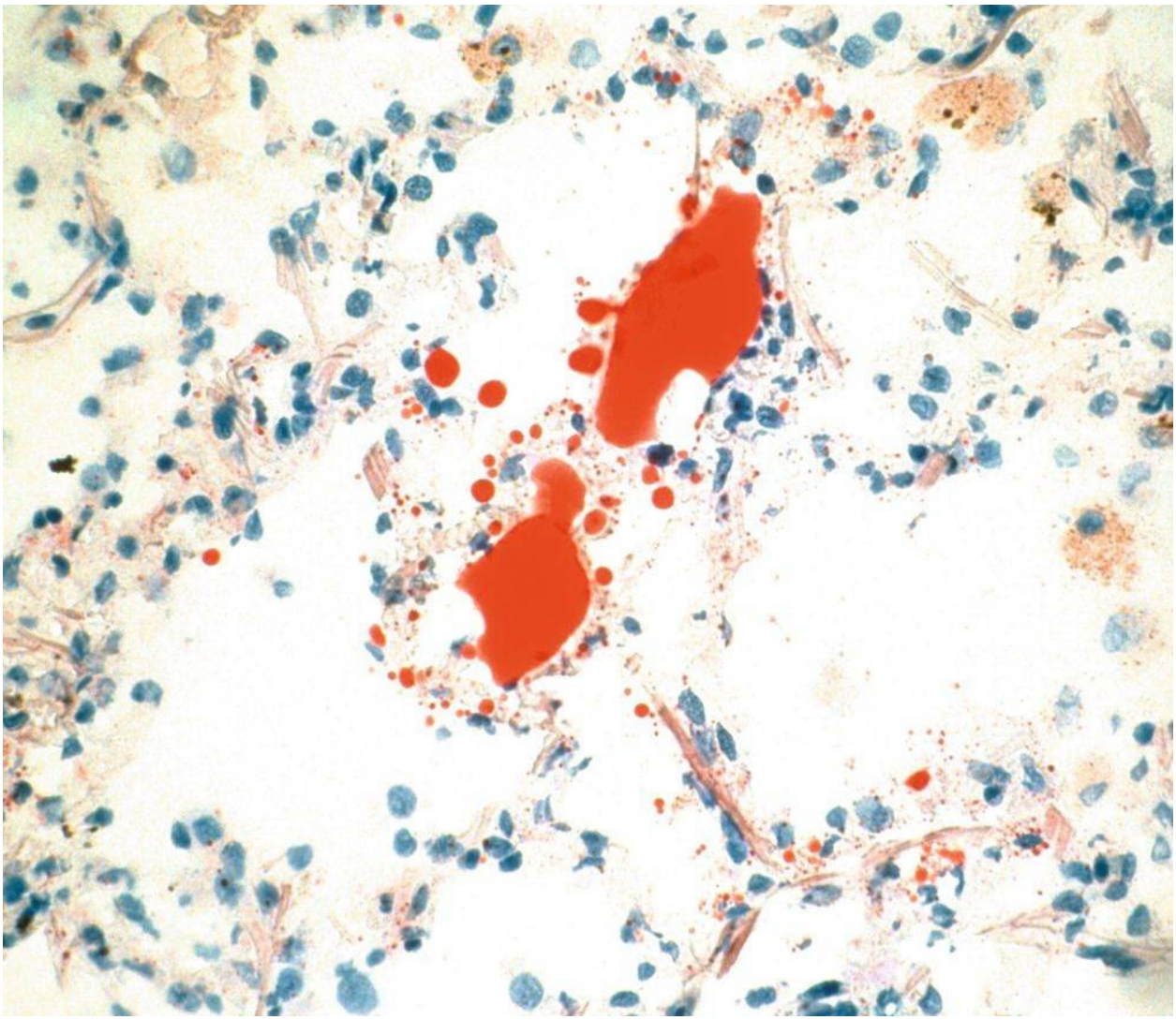

FIGURE 20-12 Mucicarmine stain

As its name implies, mucicarmine is used to localize mucin, which it stains a deep red color. The cytoplasm appears a light, salmon pink, nuclei are stained bluish-black, and connective tissue is stained a yellowish orange color. (Reprinted from Rubin E, Strayer DS, et al., eds. Rubin's Pathology. Clinicopathologic Foundations of Medicine, 7th ed. Baltimore: Lippincott Williams & Wilkins, 2014. p. 740, with permission.)

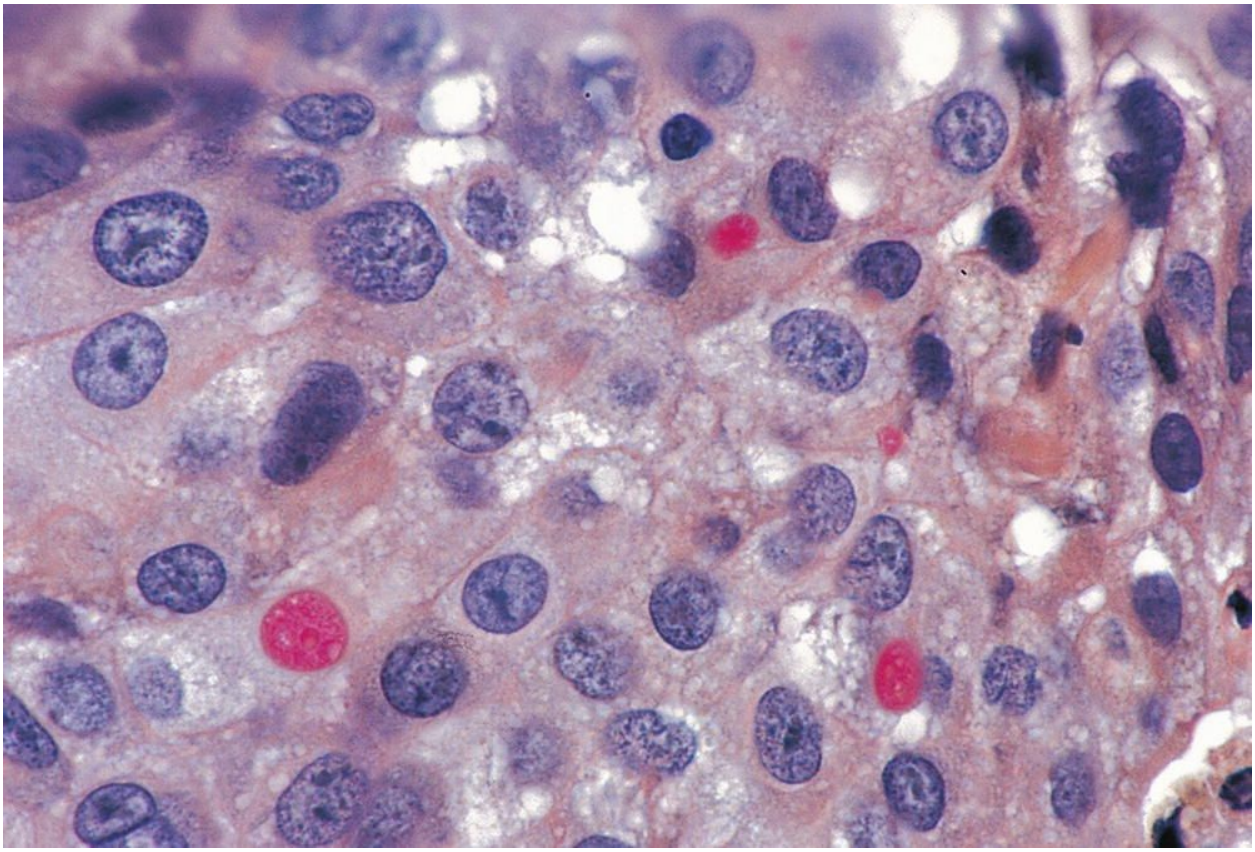

FIGURE 20-13 Safranin-O

Safranin-O is used to localize granules of mast cells, cartilage matrix, and mucin of goblet cells, all of which stain orange to red. Nuclei appear dark blue to black. (Reprinted from Mills SE, ed. Histology for Pathologists, 4th ed. Philadelphia: Lippincott Williams & Wilkins, 2012. p. 120, with permission.)

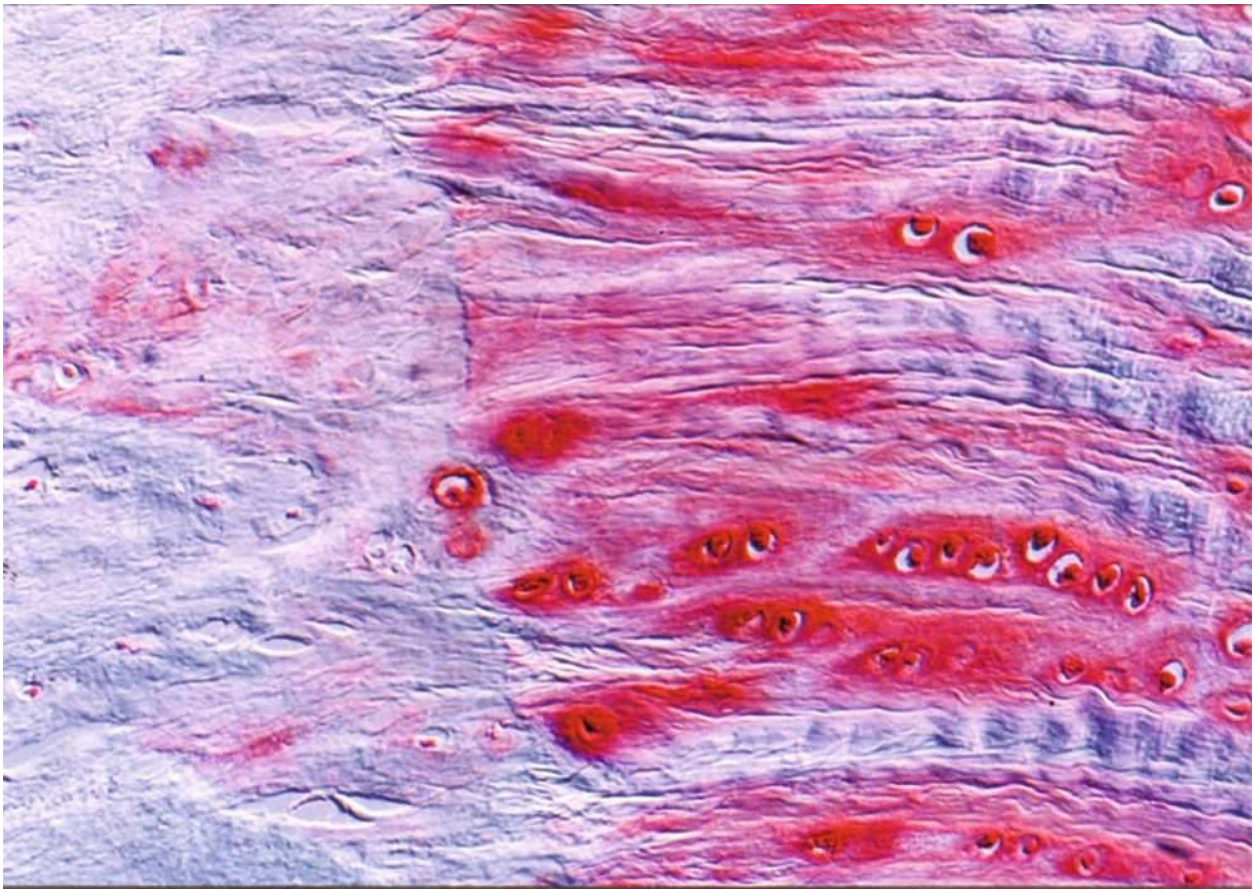

FIGURE 20-14 Toluidine blue

Toluidine blue is a metachromatic stain in that it changes color with specific substances, such as the granules of mast cells and cartilage matrix, both of which stain a reddish-purple color. It acts as a normochromatic stain in that acidic components of the cell, such as ribosomes and nuclei, stain blue. Toluidine blue is especially useful in staining thin, plastic-embedded tissue sections. (Reprinted from Mills SE, ed. Histology for Pathologists, 4th ed. Philadelphia: Lippincott Williams & Wilkins, 2012. p. 220, with permission.)

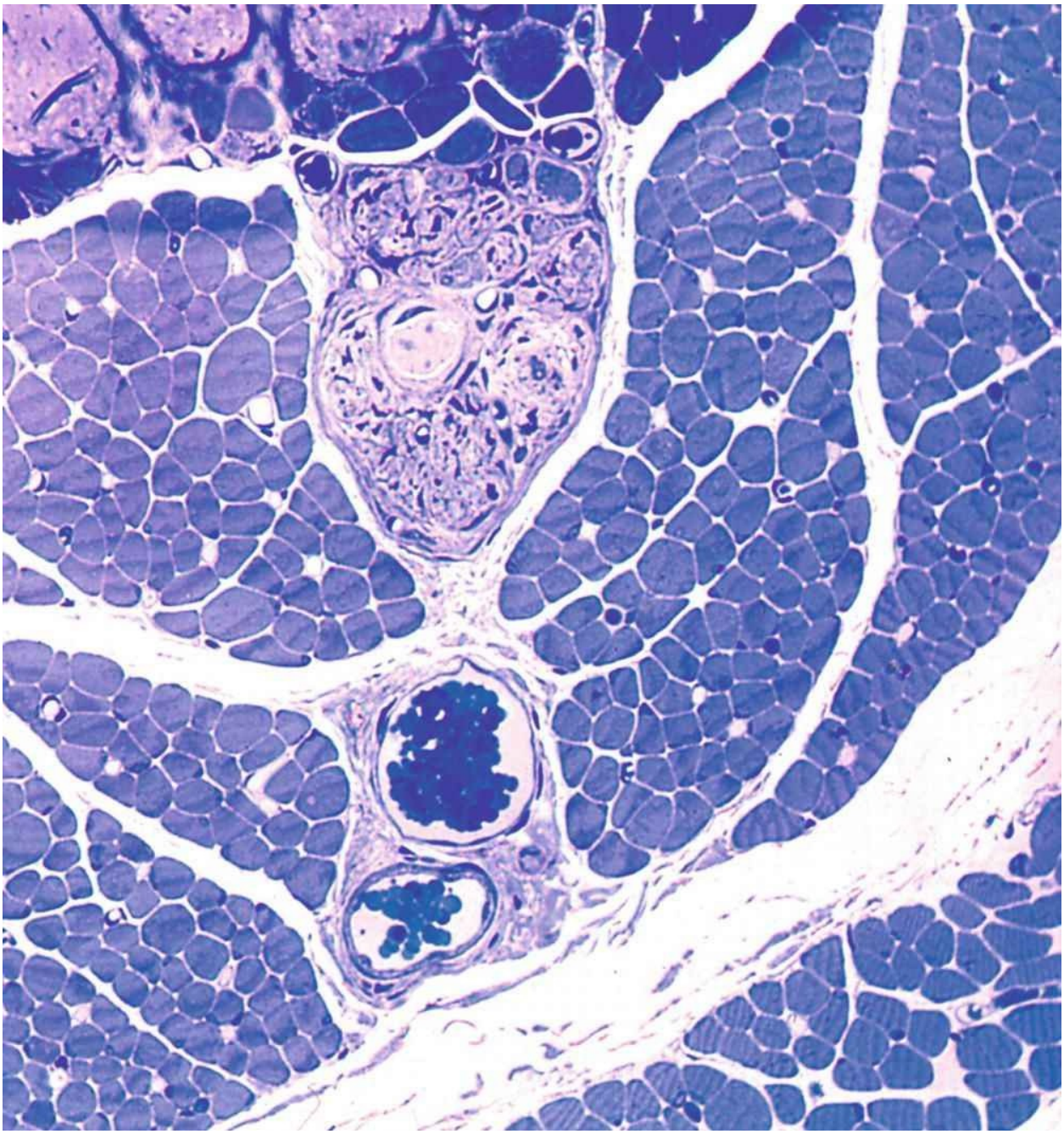

Transmission Electron Microscopy

Transmission electron microscopes, unlike light microscopes, use electron beams as their light source. Because electrons have a negative charge, it is possible to use electromagnets to focus and spread the electron beams in a manner that is analogous to the use of glass lenses in compound light microscopy. Since the resolving power of a microscope is indirectly dependent on the wavelength of

the light source, the much shorter wavelength of electrons provide TEM a thousand-fold greater resolving power than that of a light microscope (0.2 nm vs. 200 nm).

The basic processing techniques for TEM are the same as for light microscopy with the difference that the tissue samples have to be much smaller—no larger than 1 mm^3 because the fixatives and the heavy metal stains do not penetrate as well as those of light microscopy. Additionally, the tissues must be embedded in a much harder embedding material, namely, epoxy resins (e.g., epon and araldite), and the sections must be much thinner, usually between 25 and 100 nm so that the electrons are not absorbed by the embedding material. The sections, procured by glass or diamond knives, are placed on perforated copper disks.

The electron microscope generates a high-energy electron beam within an evacuated chamber, and the beam is spread and then focused on the specimen by electromagnets, and additional electromagnets focus the electrons on a fluorescent plate. As the electrons interact with the tissue stained with heavy metal, they lose some of their kinetic energy, and as they hit the fluorescent plate, their kinetic energy is converted into points of light. The more kinetic energy the electron lost in its interaction with the heavy metal stained tissue, the less light is produced as the electron impinges on the fluorescent plate; therefore, the image on the fluorescent screen is due to the various intensities of light produced by the interaction of the electrons with the fluorescent plate. The image may be captured by replacing the fluorescent screen by electron-sensitive film that captures a photographic record of the image or by a charge-coupled sensor that captures a digital record of the image.

Scanning Electron Microscopy

Scanning electron microscopy instead of capturing images of ultrathin sections provides a three-dimensional image of the surface of a solid object that was coated with an exceptionally thin layer of a metal (such as gold or palladium). An electron beam is directed at the specimen in an evacuated chamber, and the electrons that are not absorbed by the specimen but are reflected back (backscatter electrons) as well as those electrons that are dislodged from the heavy metal coat of the specimen (secondary electrons) are captured by electron detectors. The electron detectors are coupled to a computer that collates and interprets the image thus gained and displays it on a monitor and can also capture the image on a photographic film or capture it in a digital fashion.

Interpreting Microscopic Sections

When viewing images procured by a light or by a transmission electron microscope, one sees a two-dimensional section procured from a three-dimensional object. The task of the viewer is to reconcile the 2D image with the actual structure of the 3D object. This is a difficult task, and it takes time and perseverance on the part of the student. Figures 20-15 through 20-17 permit the student to understand how 2D images may be compiled mentally to provide the correct 3D structure.

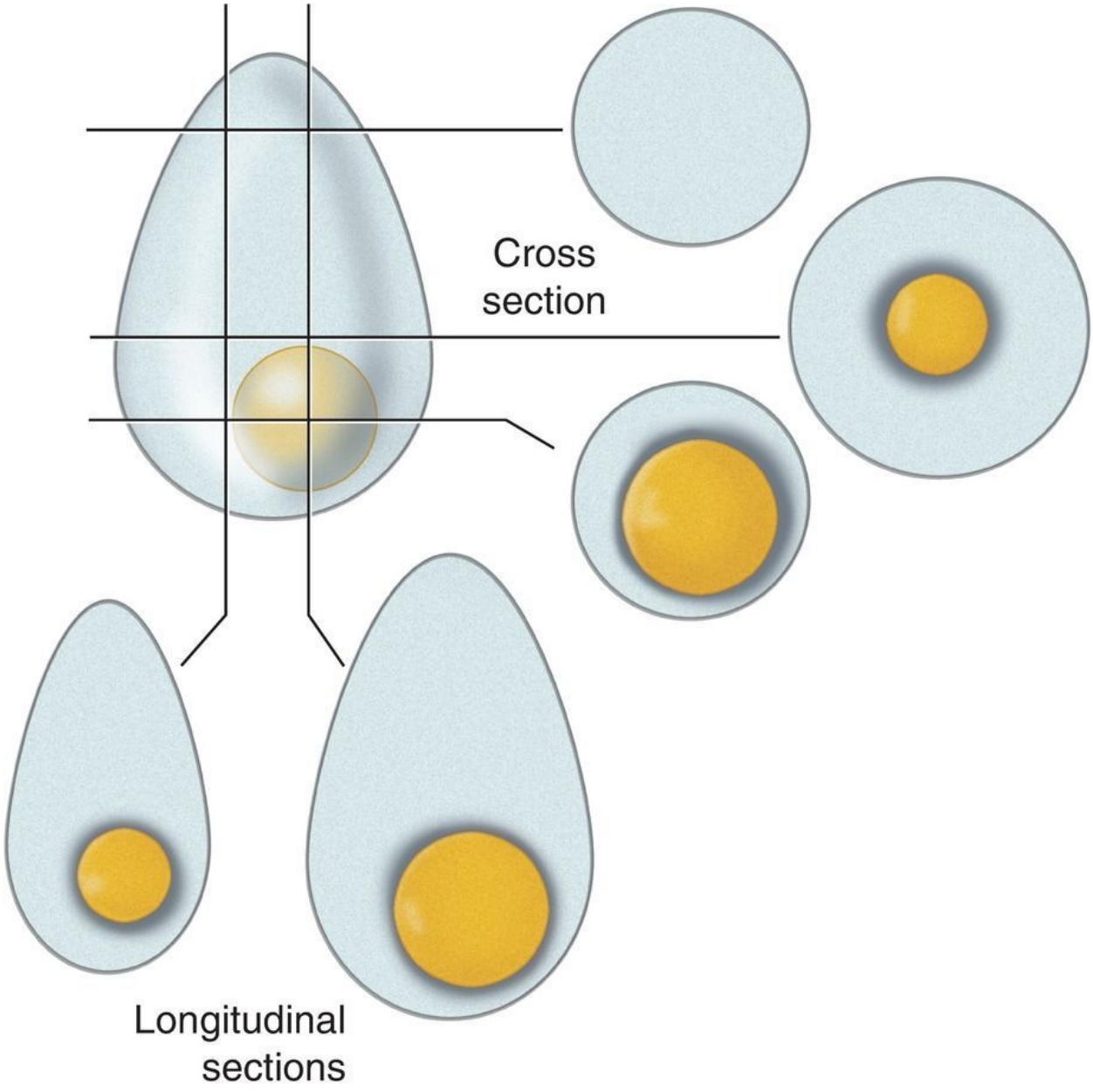

FIGURE 20-15 Hardboiled egg without its shell in cross and longitudinal sections.

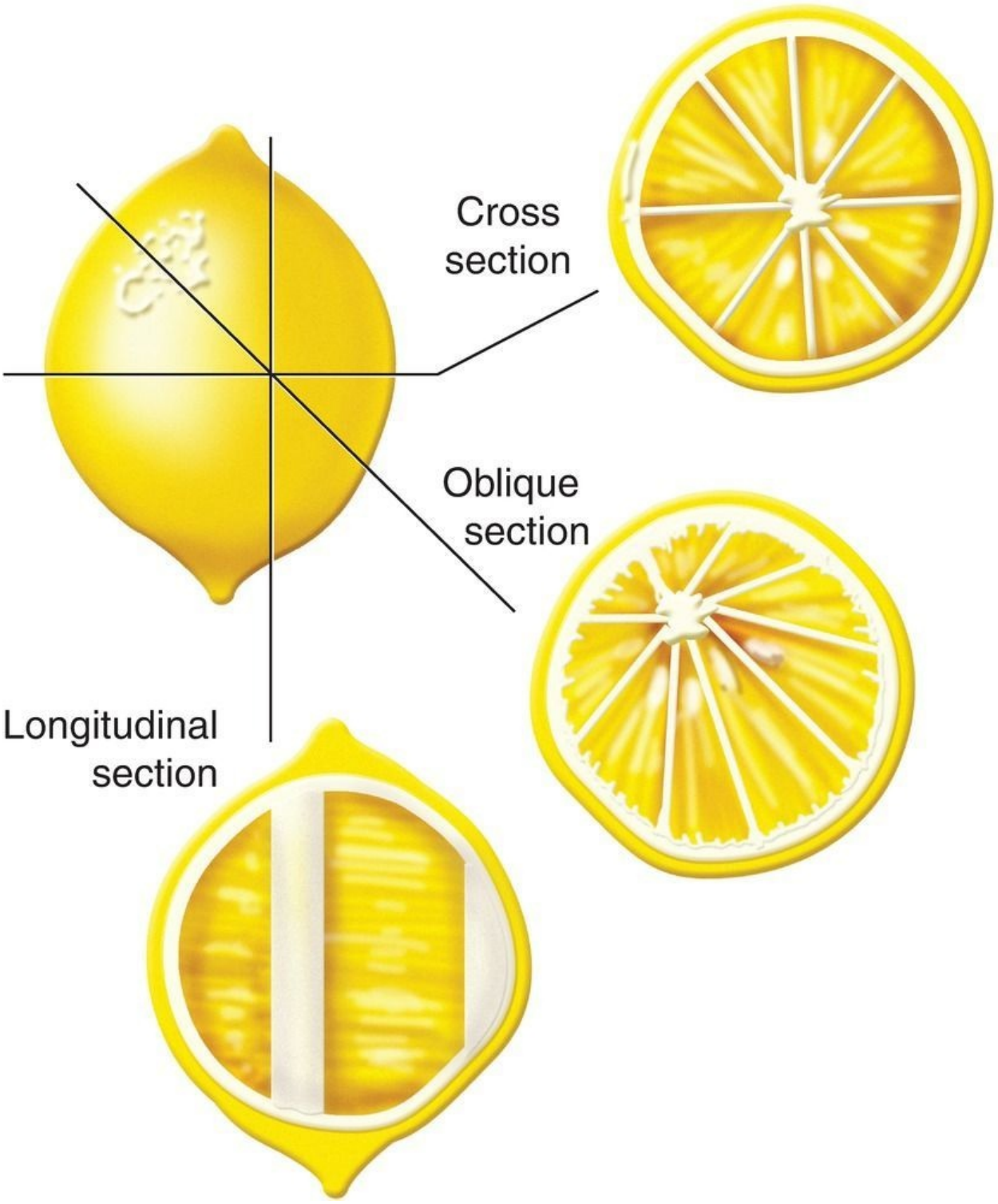

FIGURE 20-16 Lemon in cross, oblique, and longitudinal sections.

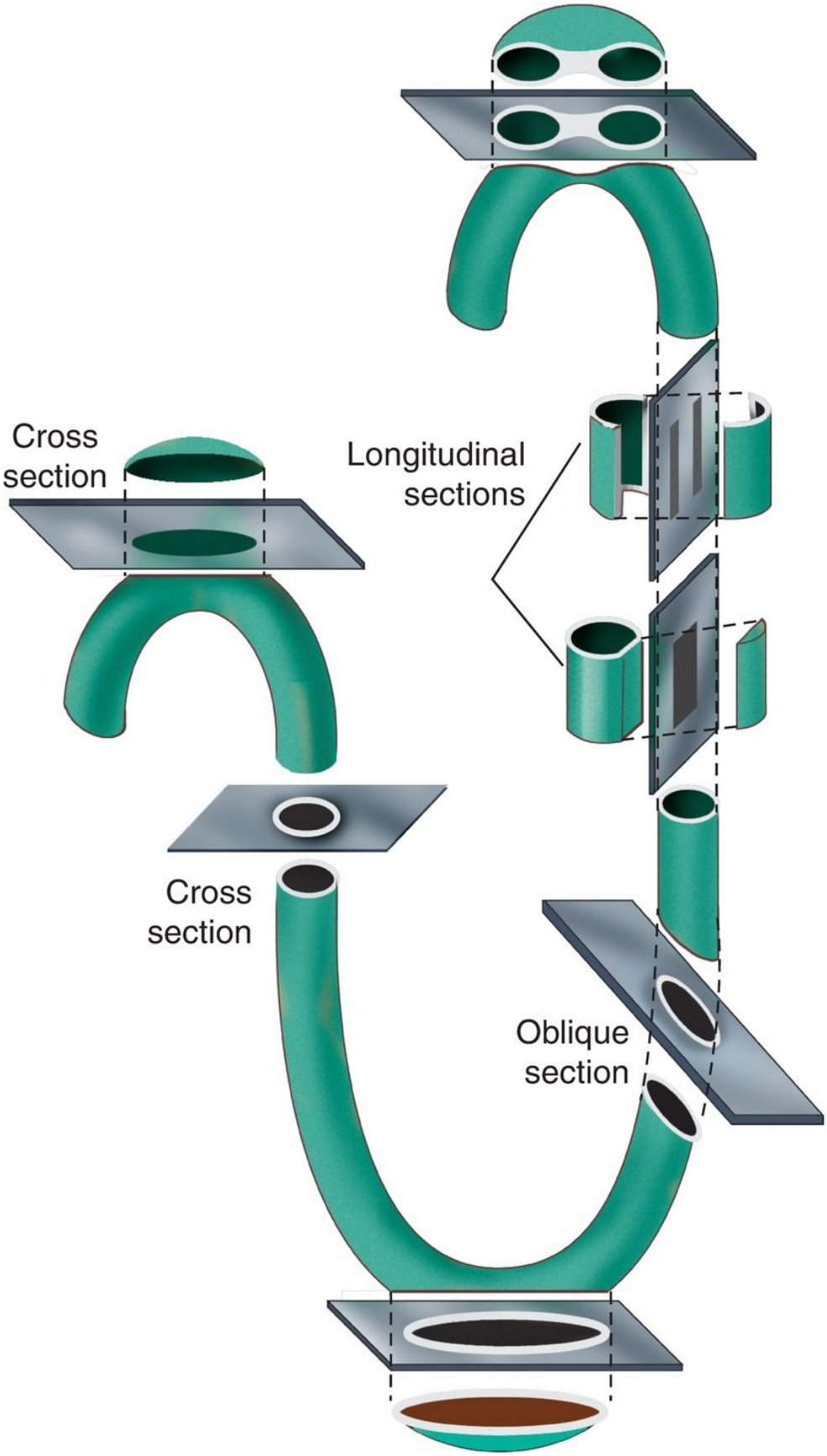
Cross
section
Longitudinal
sections
Cross
section
Oblique
section

FIGURE 20-17 Coiled garden hose in cross, longitudinal, and oblique sections.

APPENDIX

Tissues That Resemble Each Other

Histological images of different tissues and organs are easily recognizable because they have different characteristics, such as cell shape, cell composition, and mixtures of various tissues, such as epithelial types, muscle types, connective tissue elements, and a variety of other features. Just as one can easily distinguish individuals, such as friends and family members, at first glance, a student well versed in Histology has the ability to do the same when looking at histological images through the microscope, on computer monitors, or on examinations that are projected on screens. However, just as with people, some tissues or organs resemble each other to such an extent that at first glance, and sometimes even on closer observation, it is not so easy to tell them apart. Additionally, one should realize that color differences between tissues, unless specifically designed to characterize particular tissue components, should be disregarded because the intensity of the dyes used may vary depending on tissue preparation procedures. Instead, cellular morphologies, extracellular matrix distributions, and tissue architectural features should be examined in order to recognize the provenance of a particular sample. As the title of this Appendix indicates, it is designed to illustrate tissues that closely resemble each other and point out how they may be distinguished from each other.

Each page of the Appendix has four images: The top left-hand image resembles the top right-hand image, and the bottom left-hand image resembles the bottom right-hand image. The text underneath each image pair highlights the differences between them and points to the way to tell them apart.

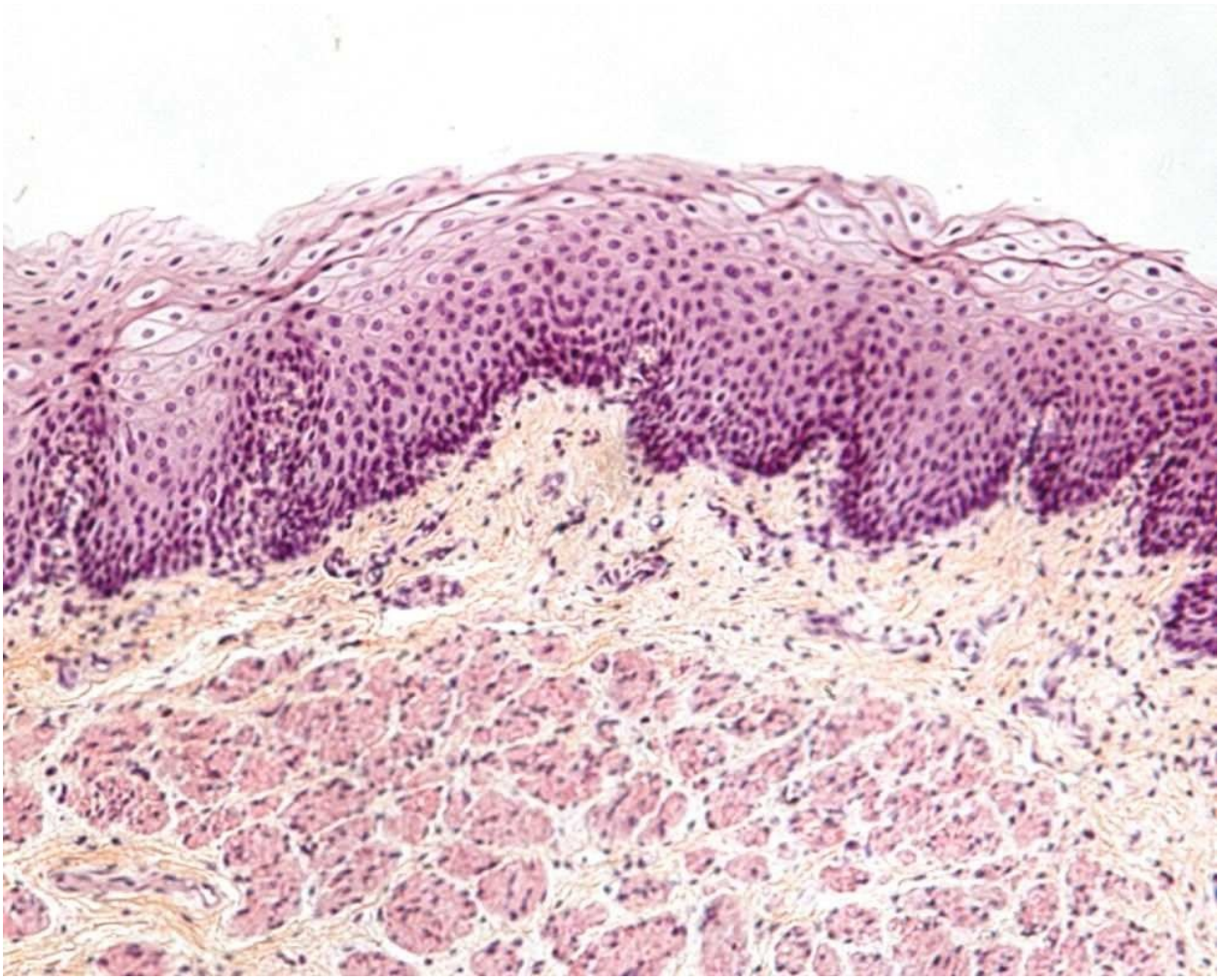

FIGURE A-1 Stratified nonkeratinized squamous epithelium is composed of numerous layers of epithelial cells where the surfacemost cells are flat.

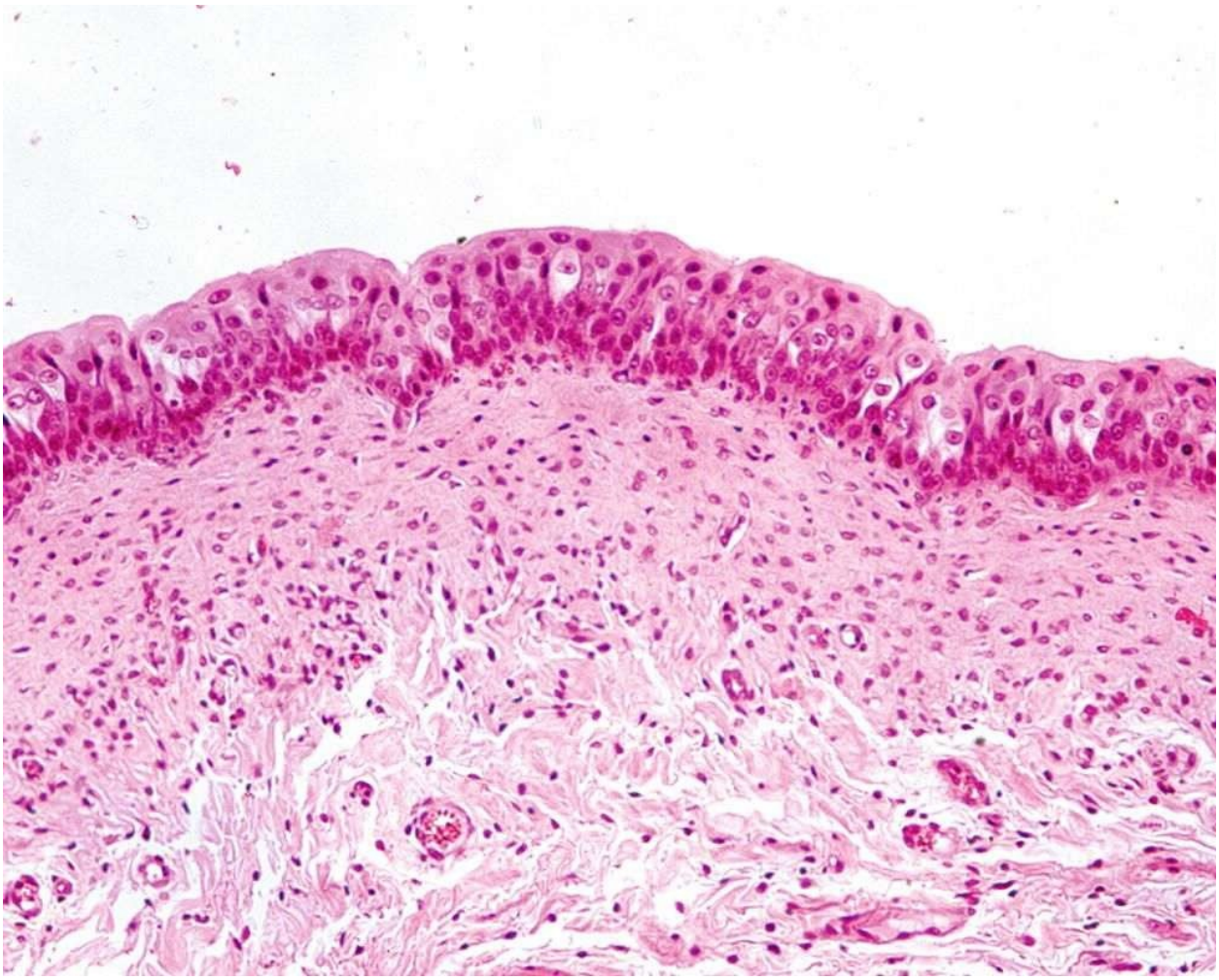

FIGURE A-2 Transitional epithelium is composed of fewer epithelial cell layers and the surfacemost layers are plump to dome shaped.

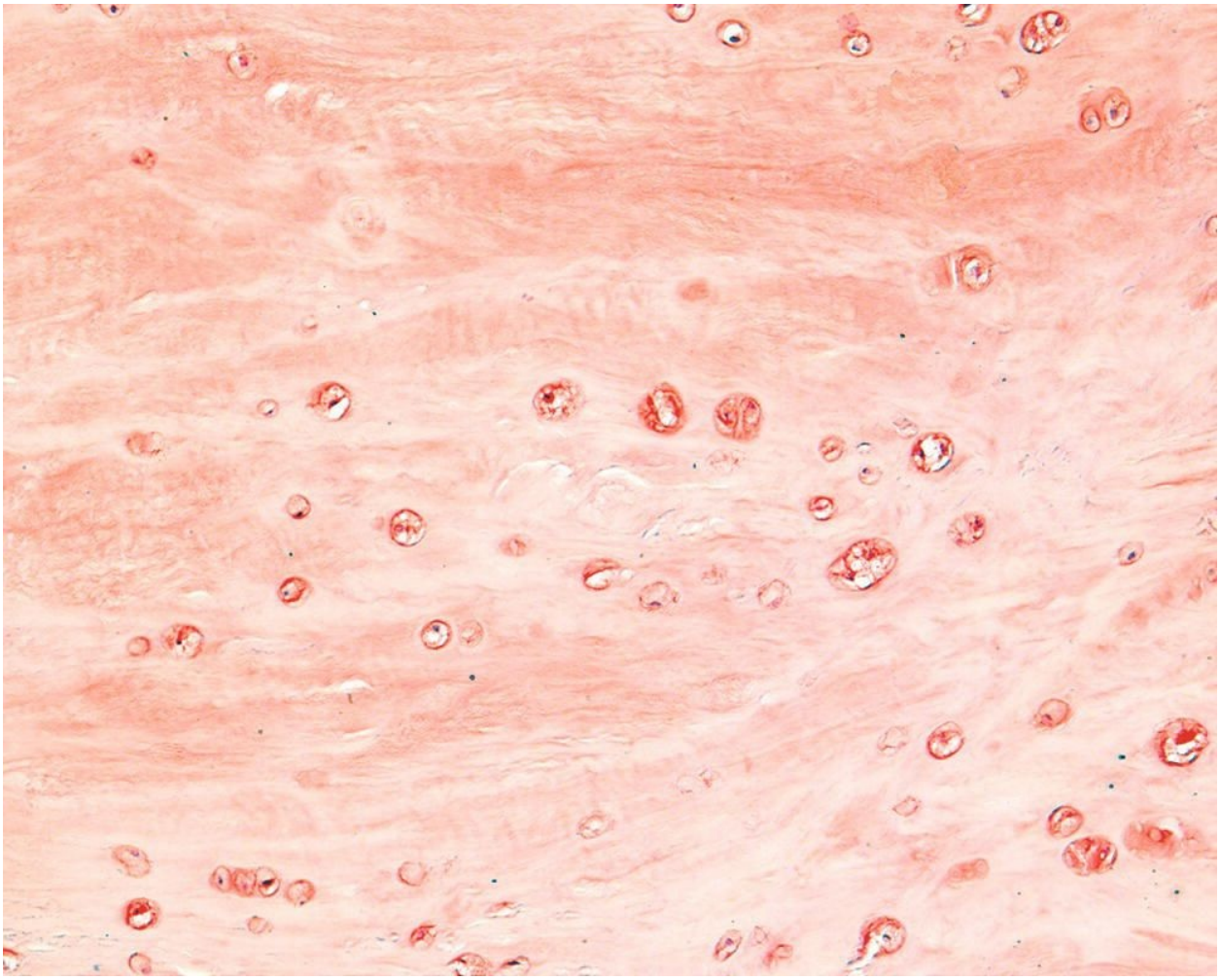

FIGURE A-3 Fibrocartilage is composed of round chondrocytes arranged in a linear fashion and the matrix displays parallel arrays of collagen fibers between rows of chondrocytes.

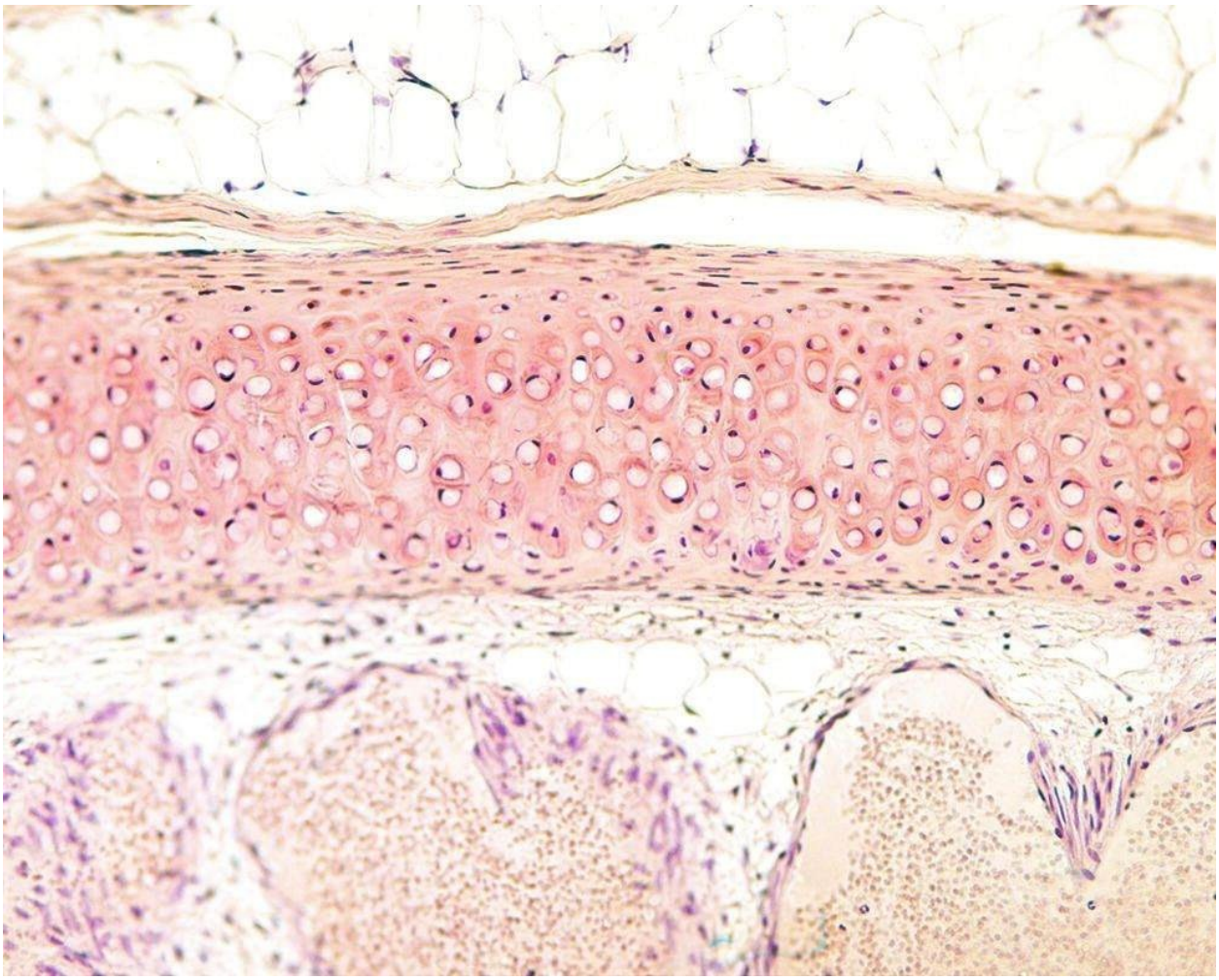

FIGURE A-4 Hyaline cartilage has flat chondrocytes at the periphery of the cartilage and round chondrocytes in the middle. The matrix is rather homogeneous, although the region surrounding the chondrocytes stains darker. Frequently, a lacuna may house two to four chondrocytes.

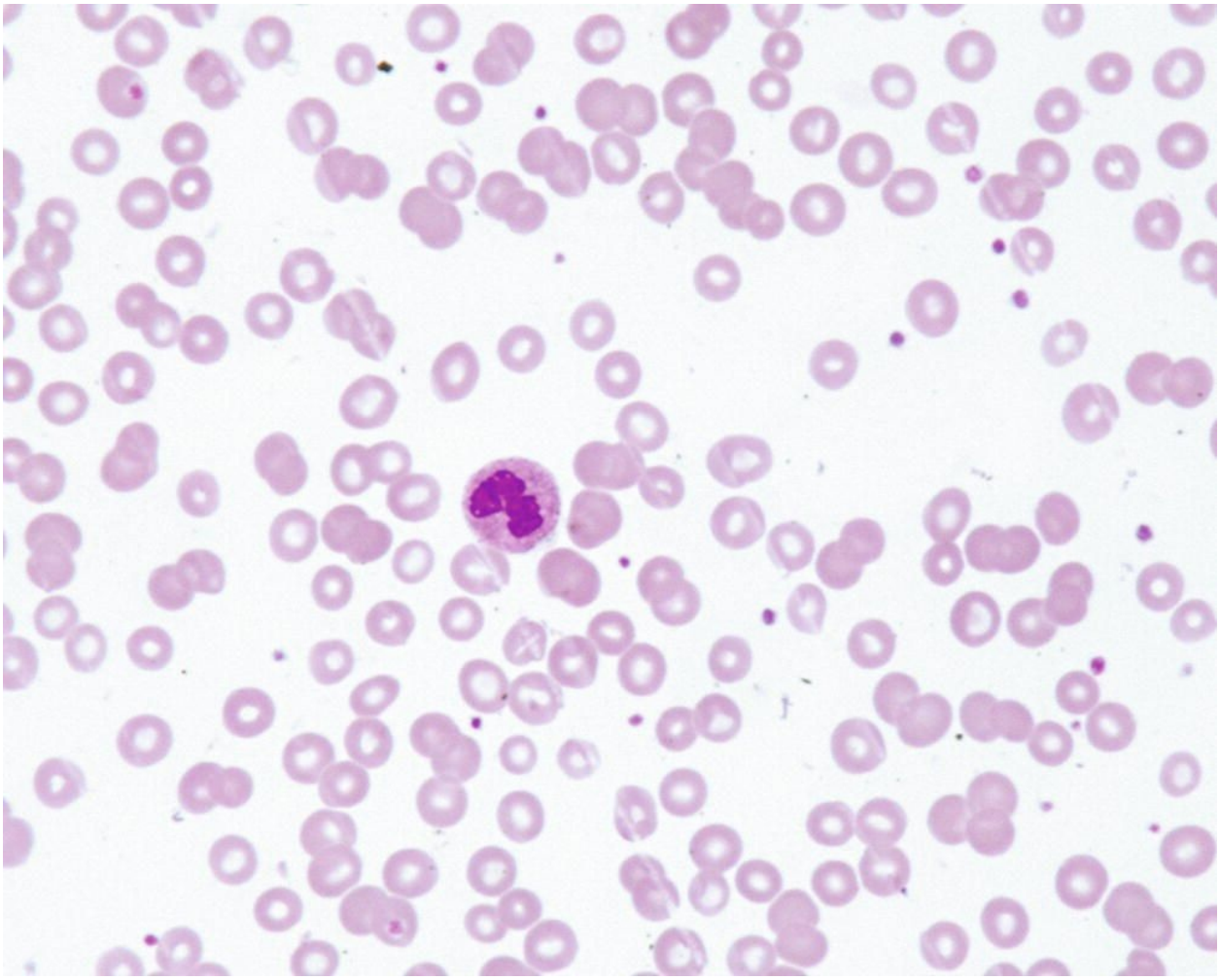

FIGURE A-5 **Monocyte** is large, and its nucleus is kidney shaped surrounded by a relatively large amount of cytoplasm.

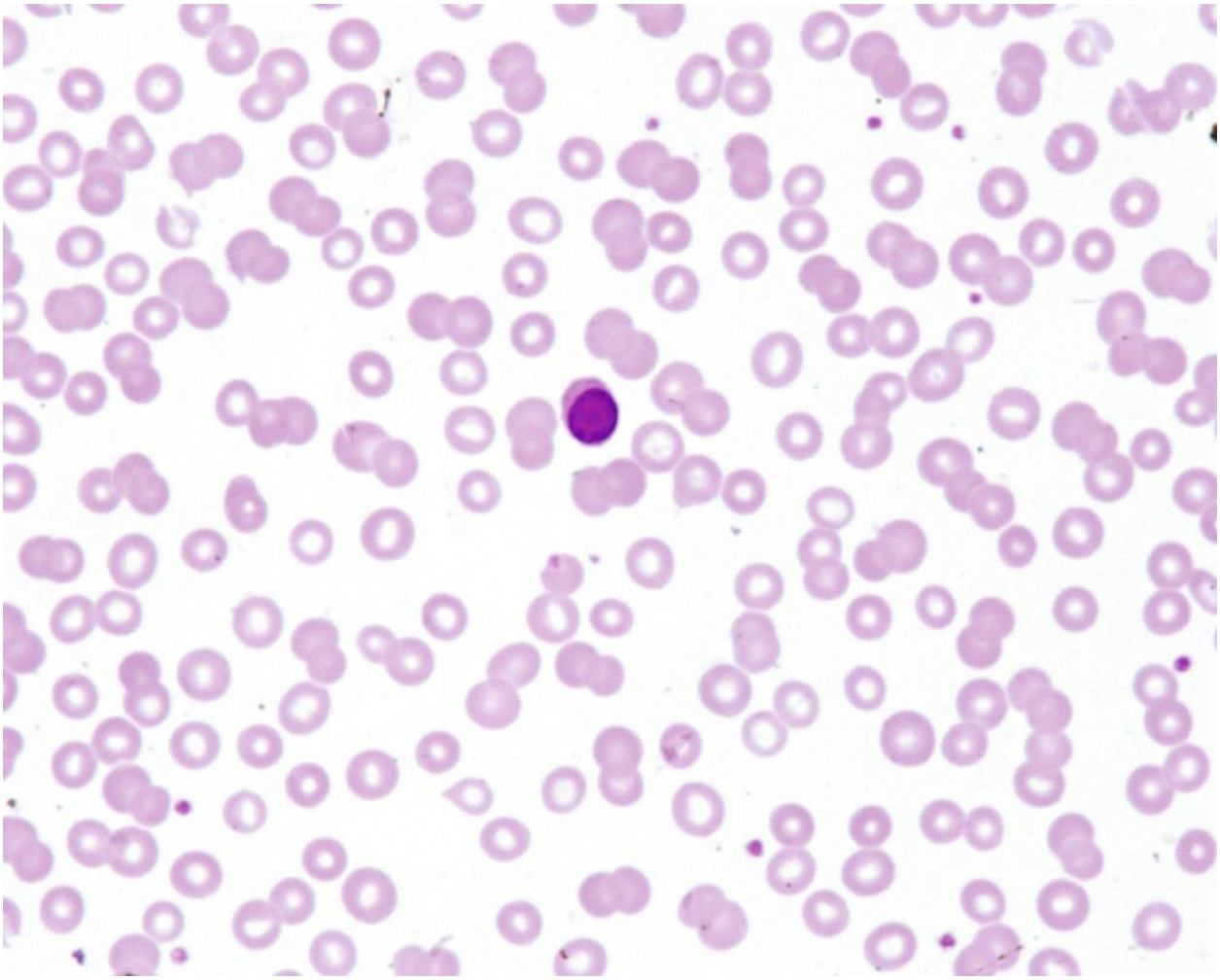

FIGURE A-6 Lymphocyte is a much smaller cell than the monocyte; its nucleus is round, denser than that of the monocyte, and occupies almost the entire cell.

FIGURE A-7 Skeletal muscle is composed of striated, long, cylindrical, multinucleated cells whose nuclei are aligned at the periphery of the cell.

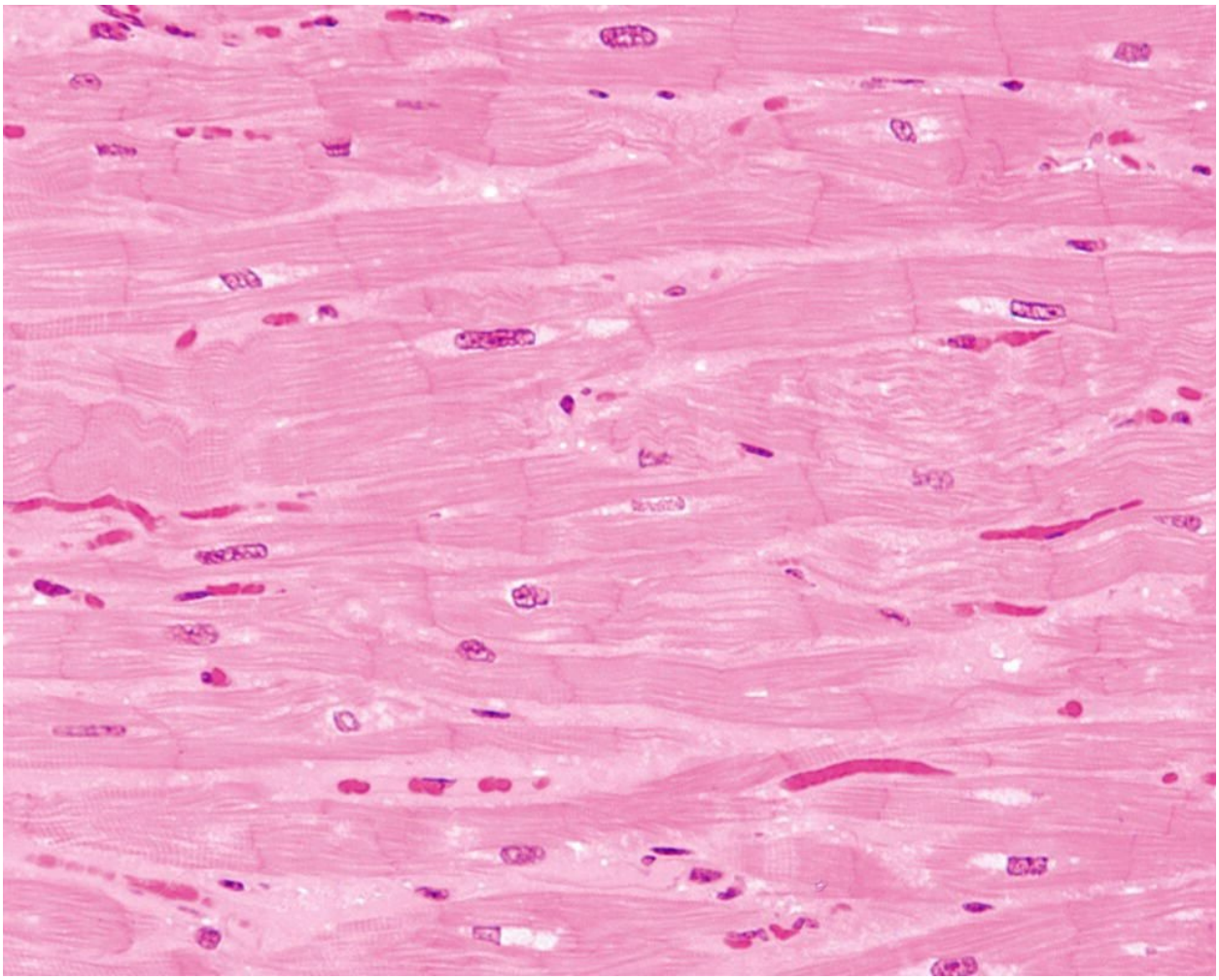

FIGURE A-8 Cardiac muscle appears to be a lot more vascular; the cells are branching, each with a single (or two) centrally placed nucleus. Cardiac muscle cells are also striated and display the presence of intercalated disks.

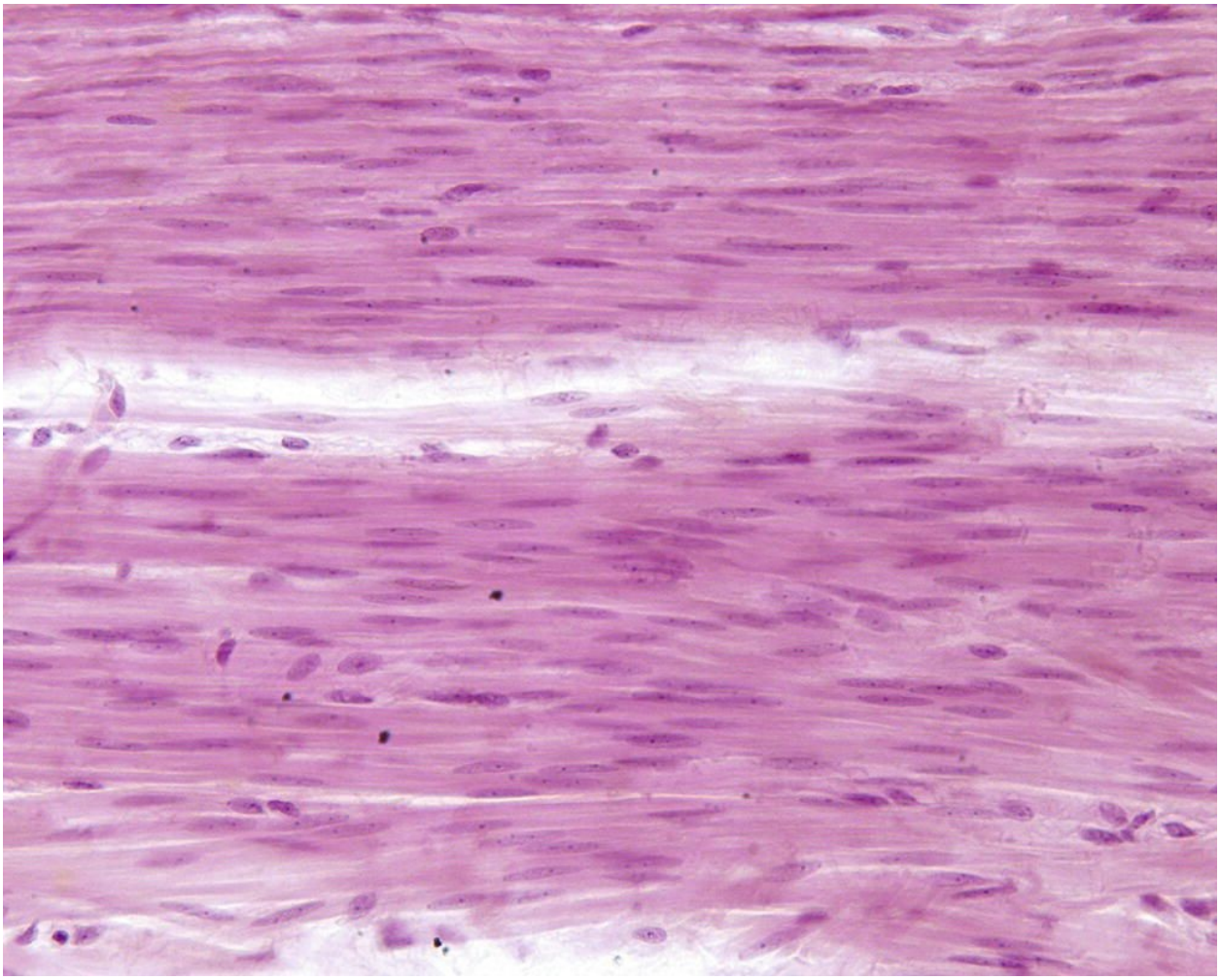

FIGURE A-9 Smooth muscle displays spindle-shaped nuclei in longitudinal section, and the muscle cells do not exhibit a wavy appearance.

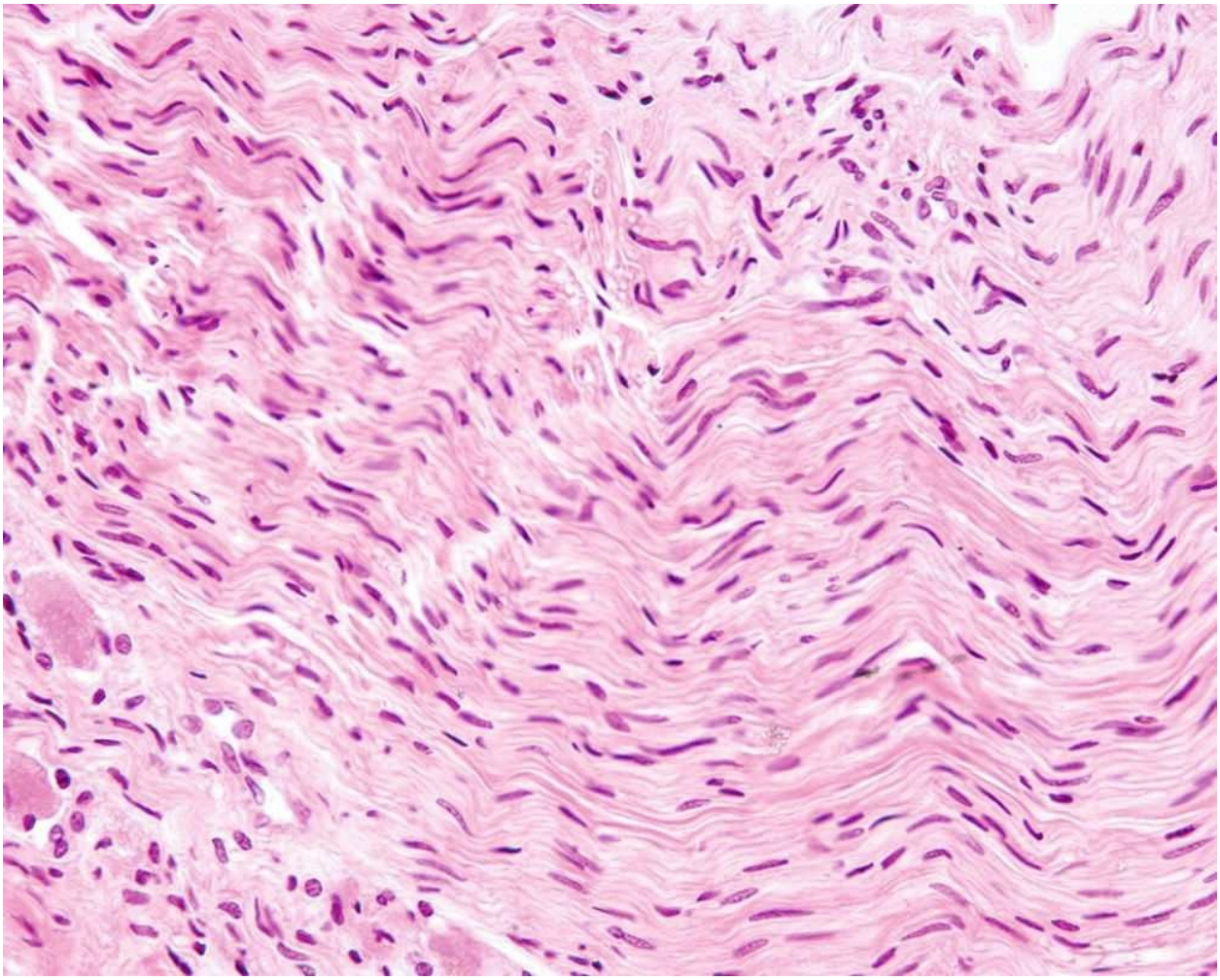

FIGURE A-10 Peripheral nerve in longitudinal section displays characteristic waviness, and the nuclei are varied in size.

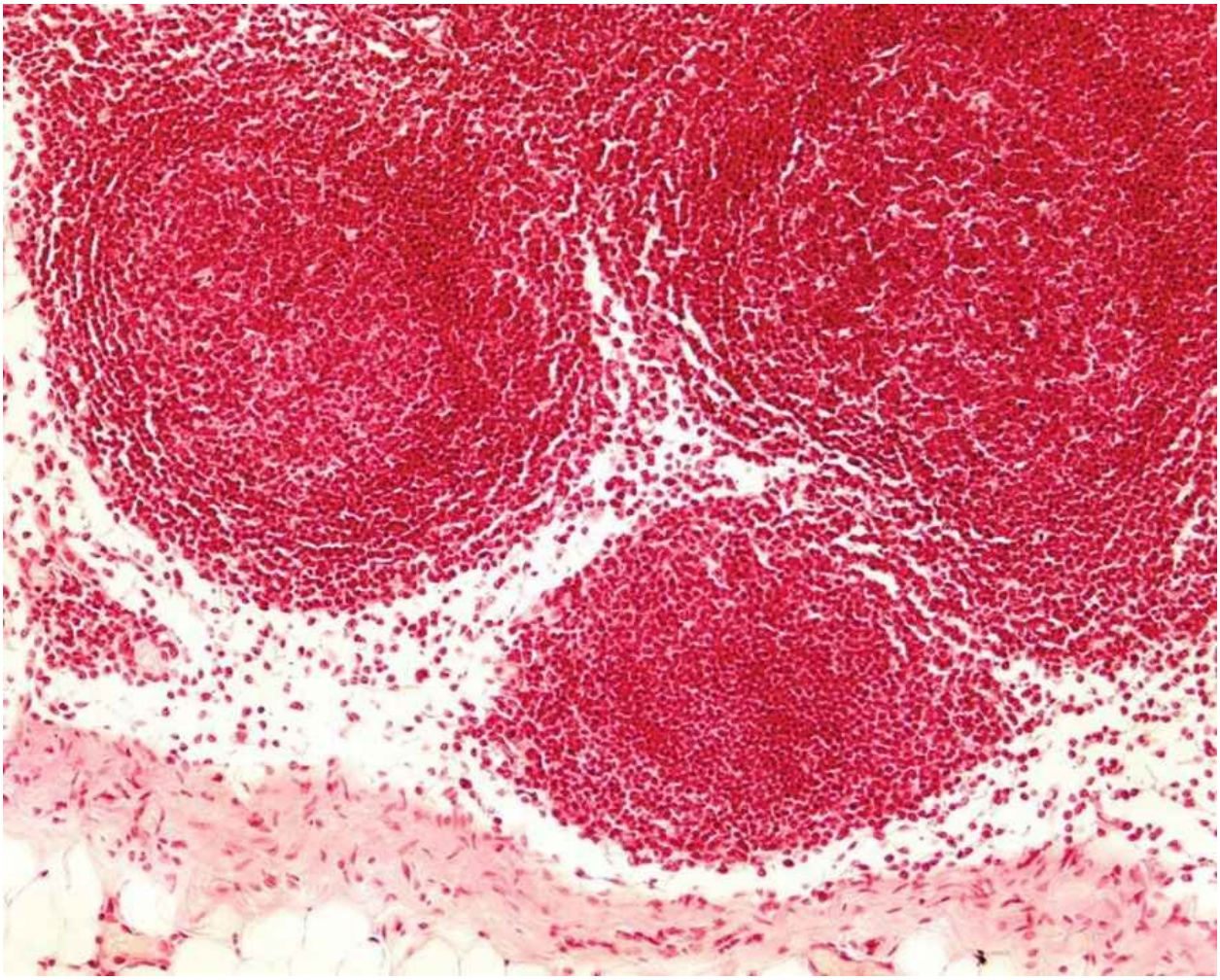

FIGURE A-11 The cortex of a **lymph node** is characterized by the presence of a subcapsular sinus and the presence of lymphoid nodules usually with a germinal center.

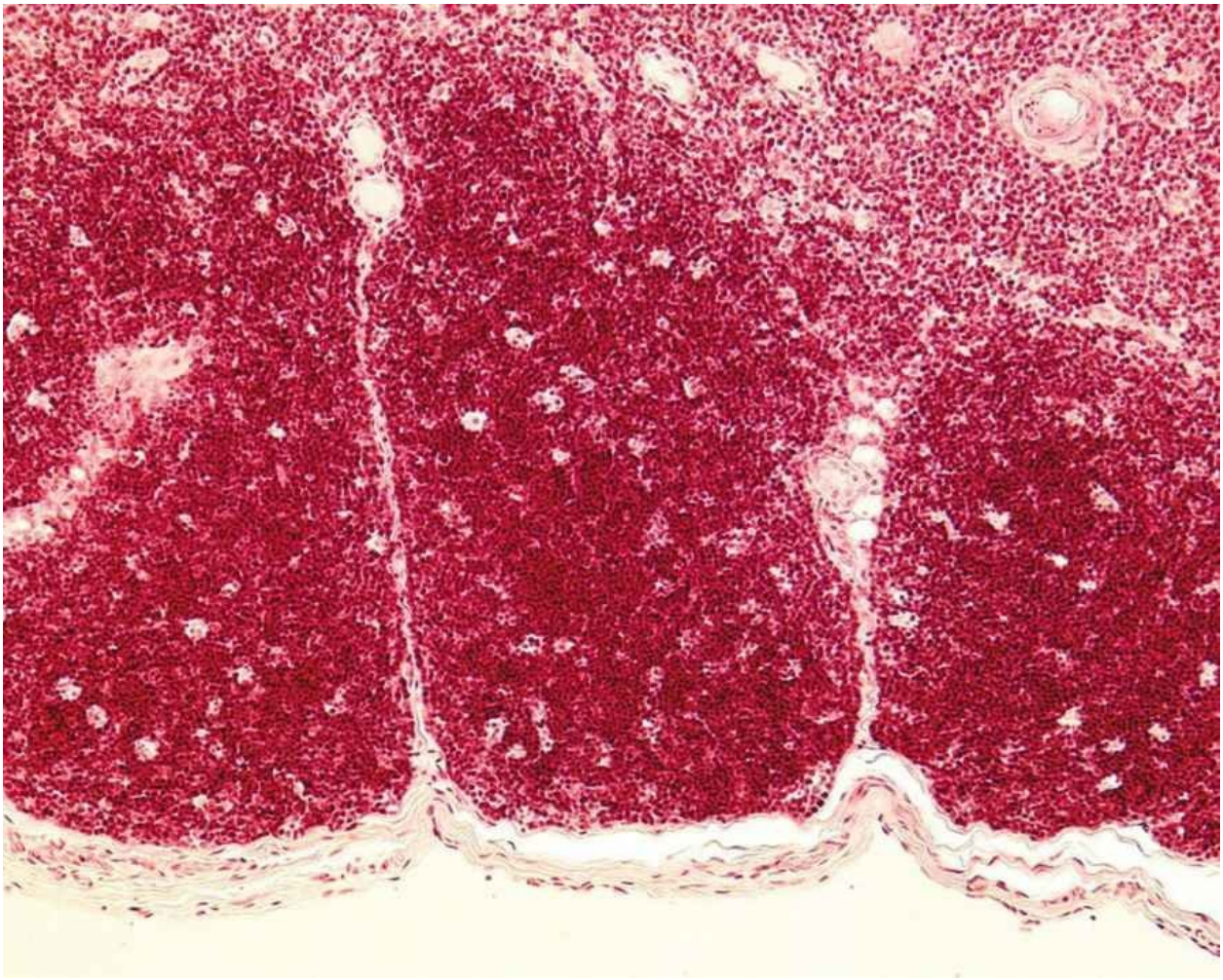

FIGURE A-12 The **thymus** possesses a dark cortex without the presence of lymphoid nodules. The medulla is lighter in color than the cortex and displays the presence of thymic corpuscles (Hassall's corpuscles).

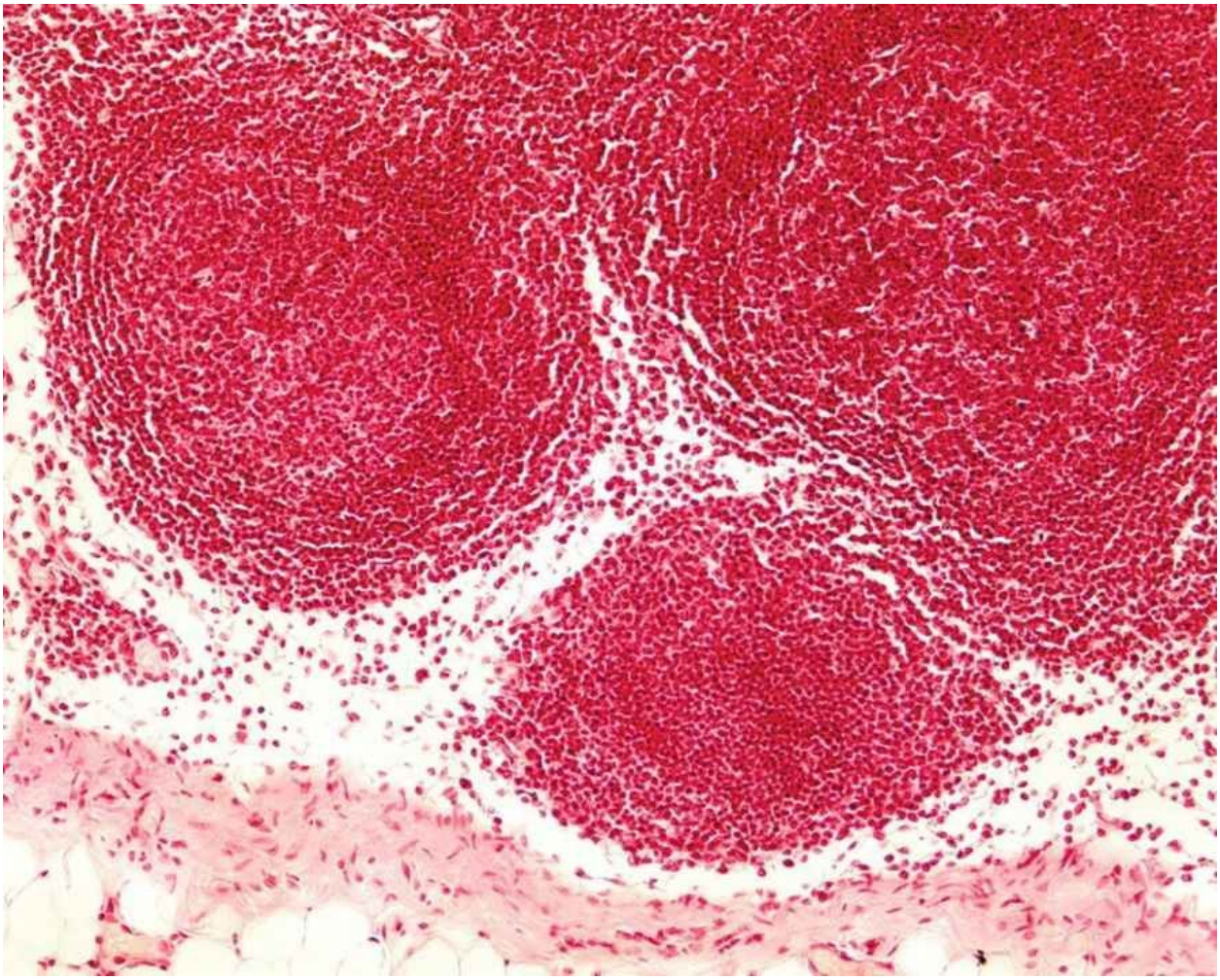

FIGURE A-13 The cortex of a **lymph node** is characterized by the presence of a subcapsular sinus and the presence of lymphoid nodules usually with a germinal center.

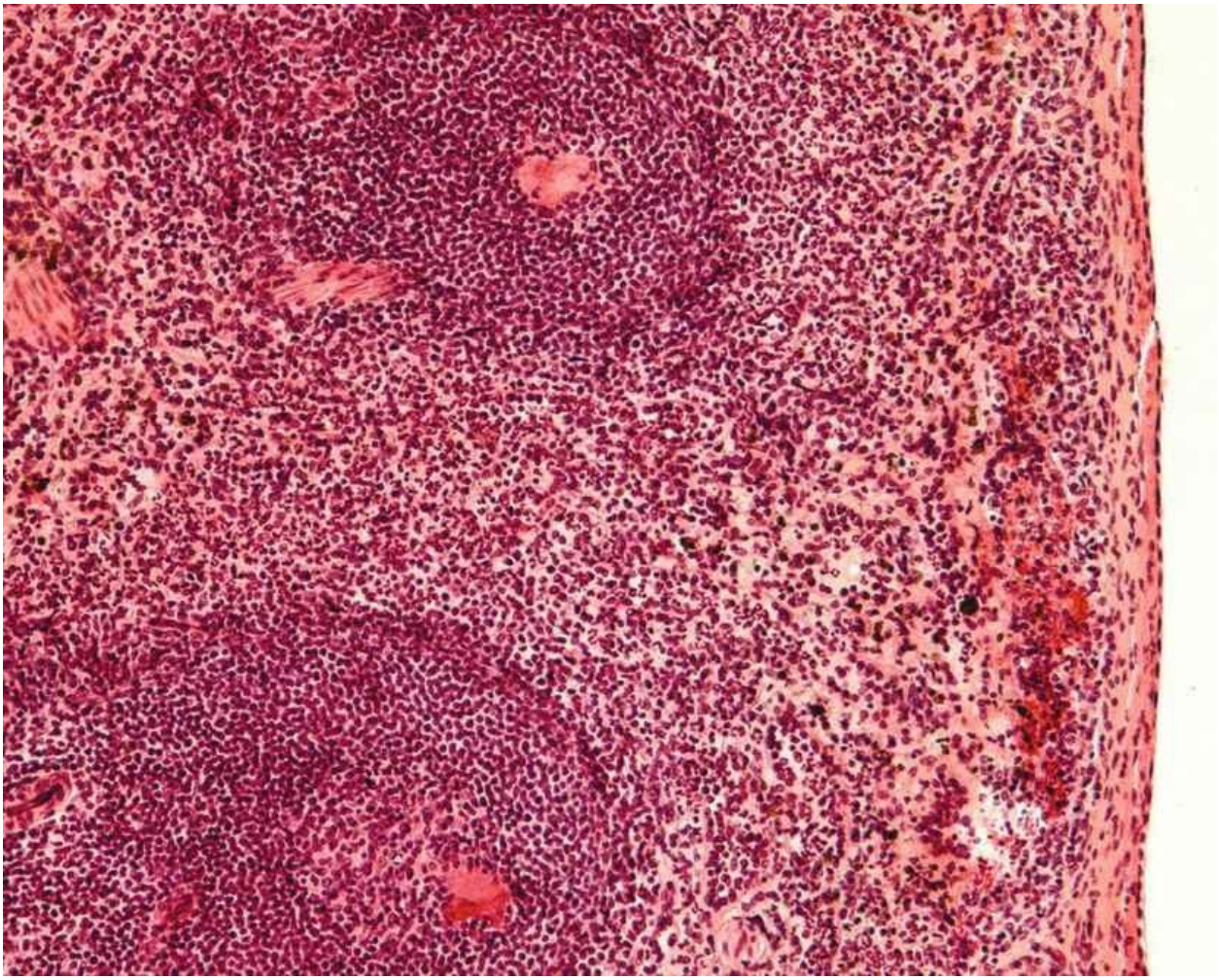

FIGURE A-14 The **spleen** does not have a cortex or a medulla; instead, it has red pulp and white pulp. Lymphoid nodules of the periarterial lymphoid sheaths of the spleen display characteristic central arteries.

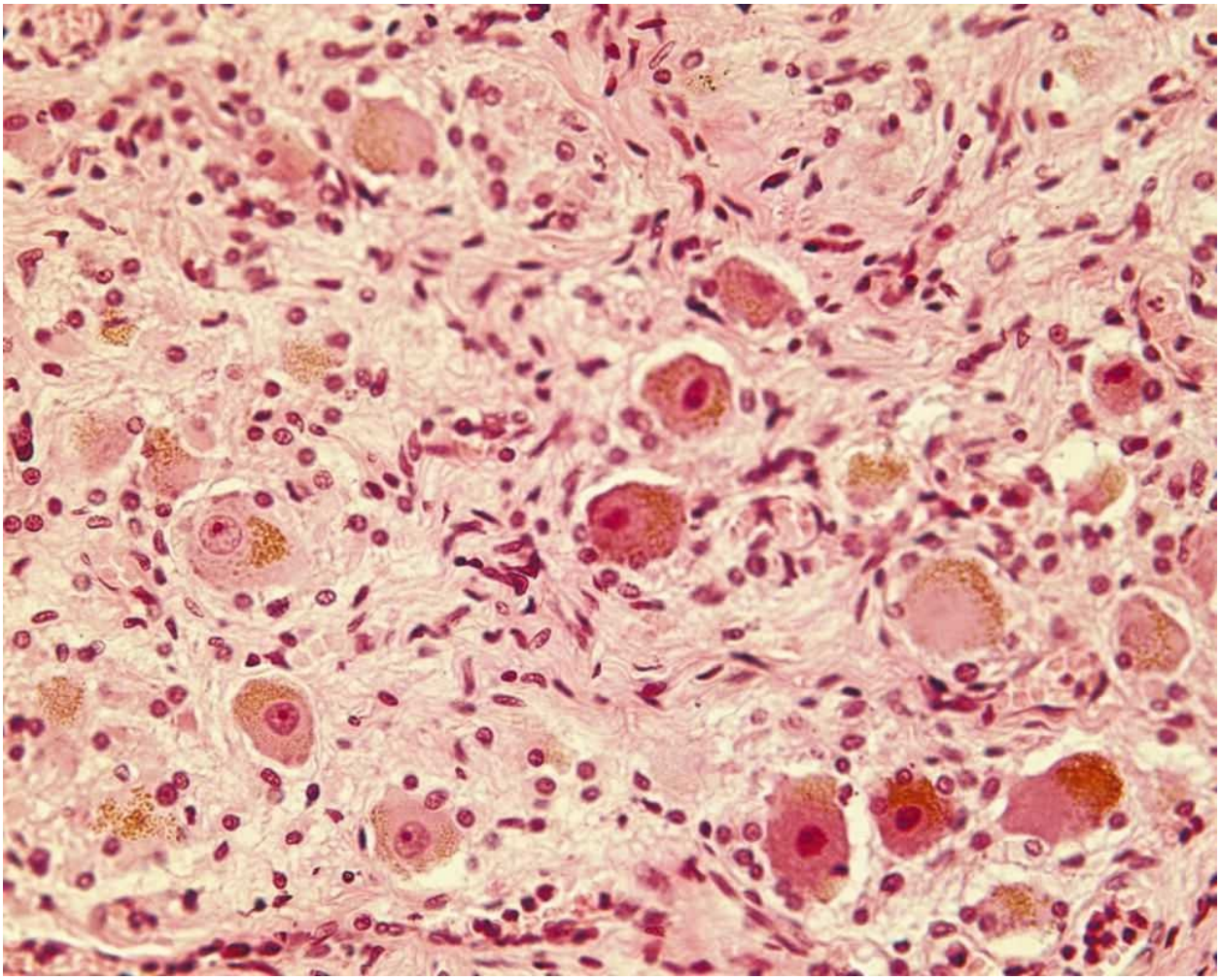

FIGURE A-15 The **dorsal root ganglion** displays nuclei that are usually centrally located, and the cell bodies of the unipolar (pseudounipolar) neurons are surrounded by cuboidal to round capsule cells.

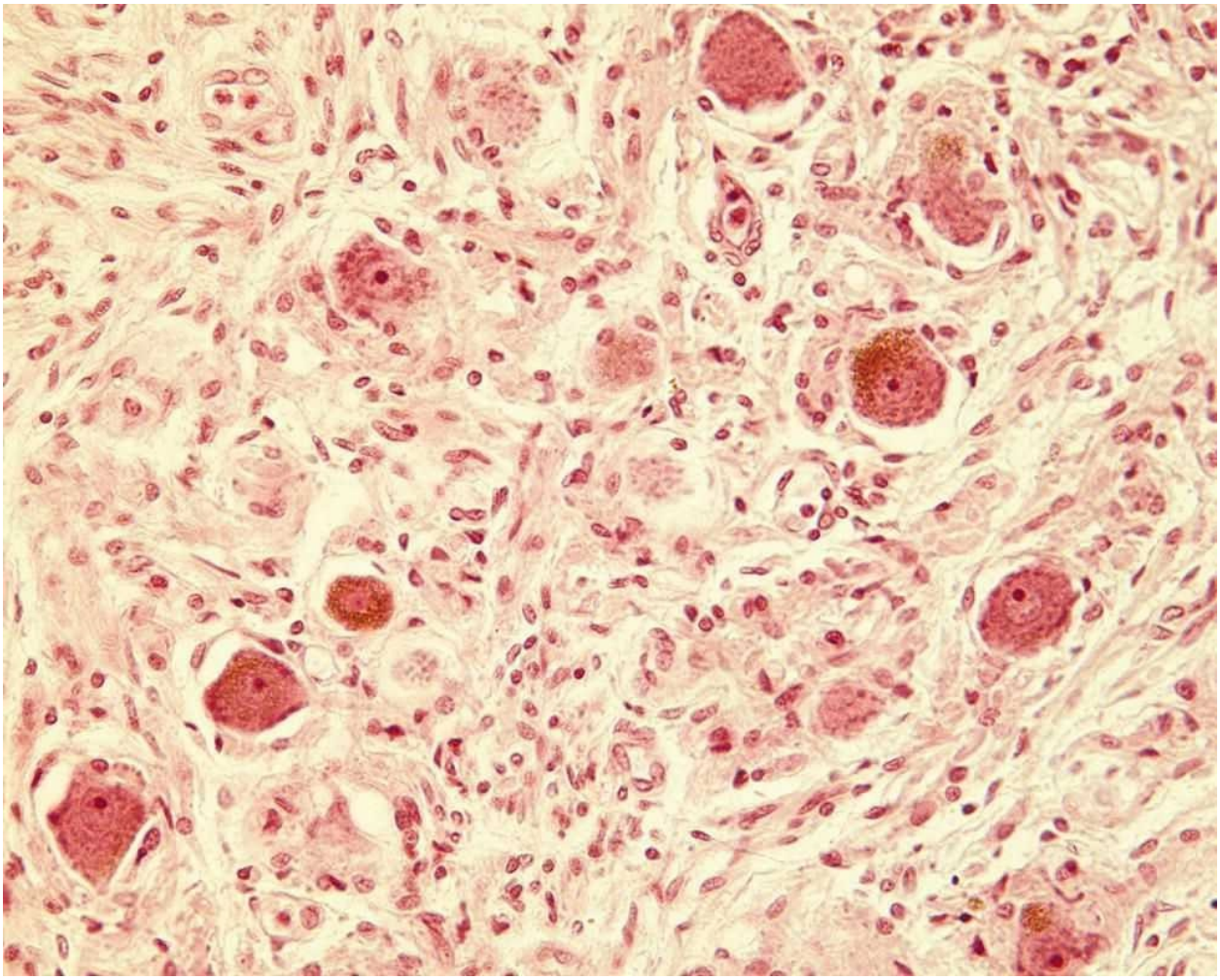

FIGURE A-16 The neurons of the **sympathetic ganglion** are multipolar, and their nuclei are more or less eccentrically located. Their soma, which frequently house lipofuscin deposits, are surrounded by flattened supporting cells.

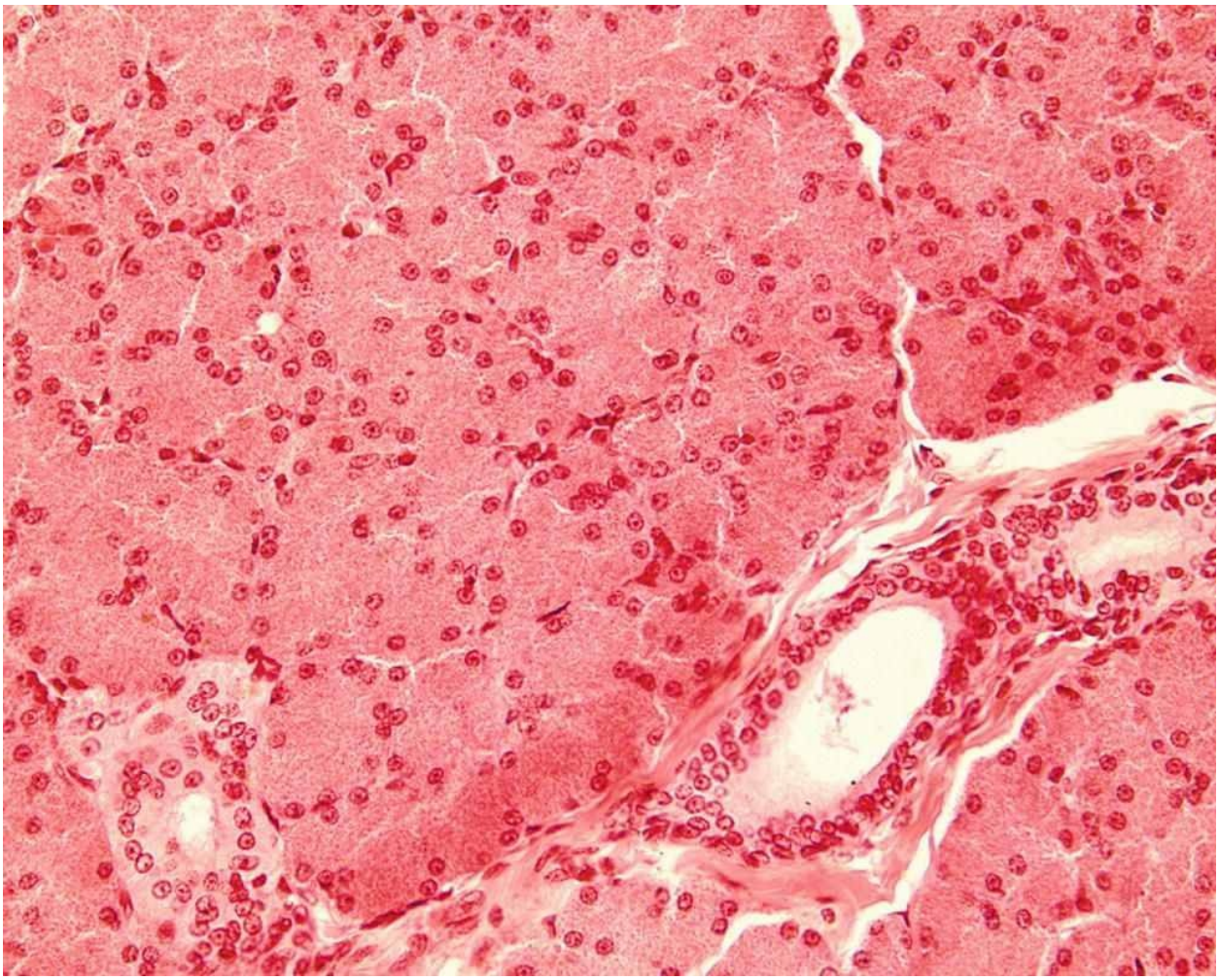

FIGURE A-17 The **parotid gland** is composed of completely serous alveoli, and the alveoli far outnumber the cross-sectional profiles of the ducts.

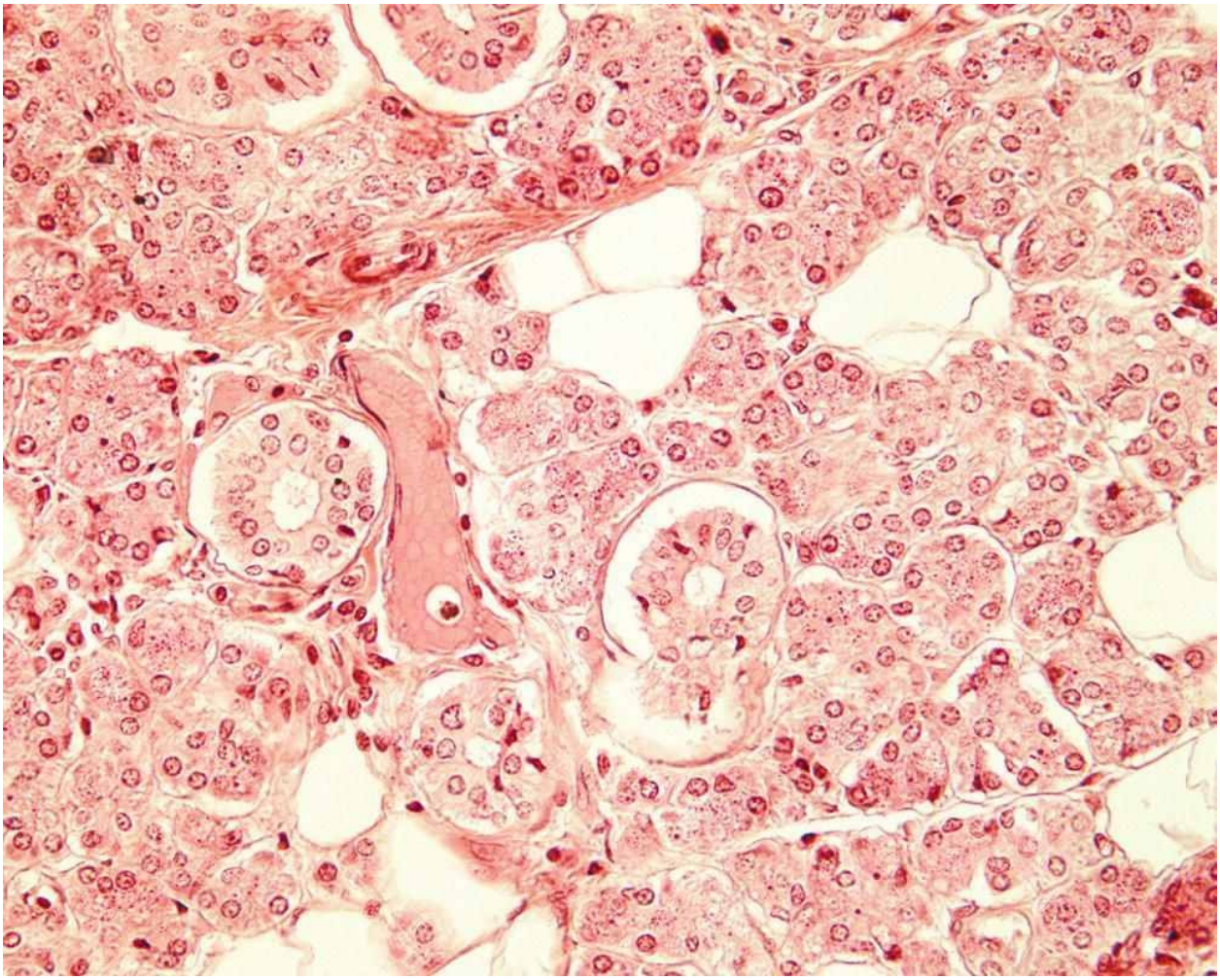

FIGURE A-18 The **submandibular gland** is composed mostly of serous alveoli, some with a cap of serous demilunes, and some mucous alveoli. There are a lot more cross-sectional profiles of ducts than in the parotid gland.

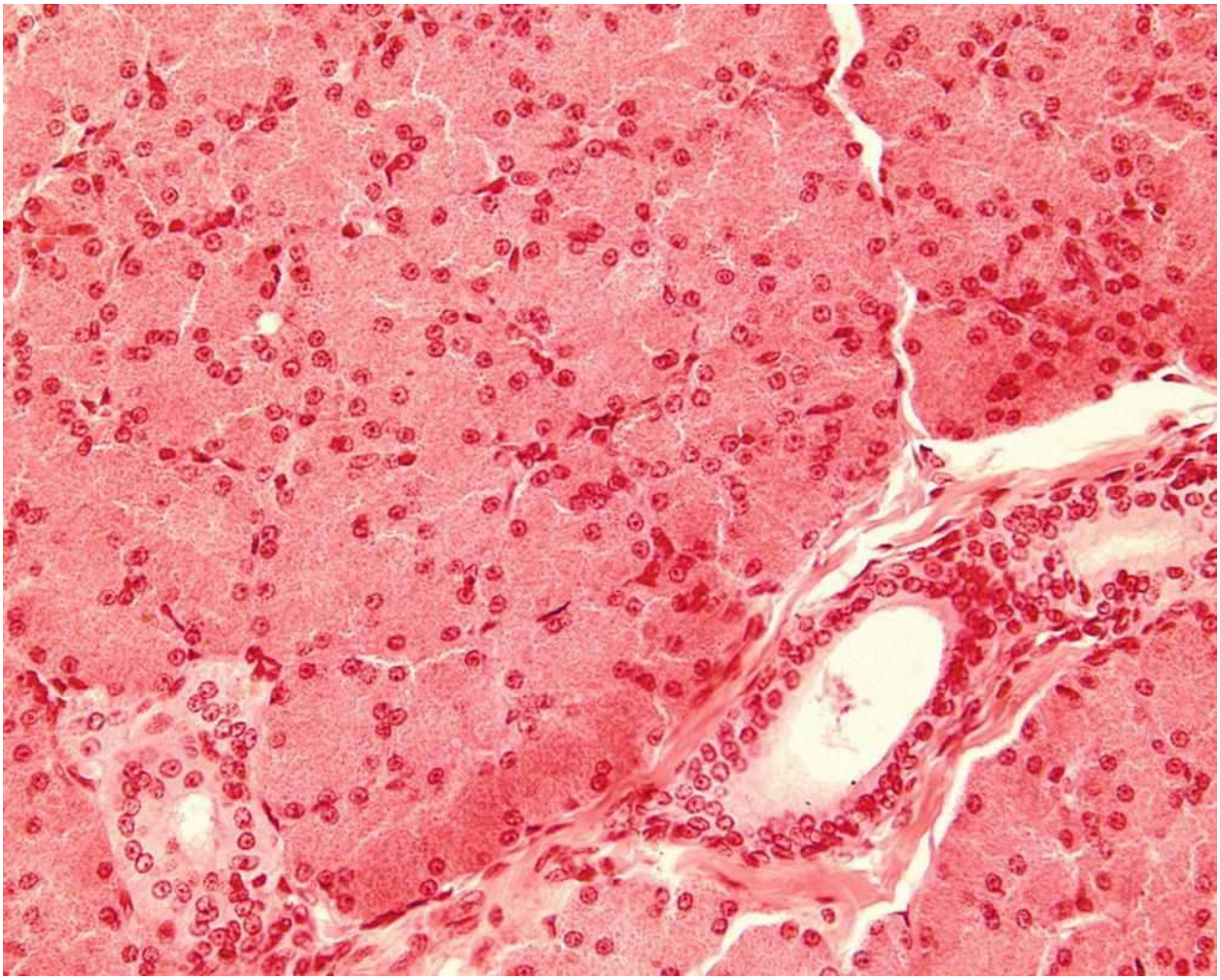

FIGURE A-19 The **parotid gland** is composed of completely serous alveoli, and the alveoli far outnumber the cross-sectional profiles of the ducts.

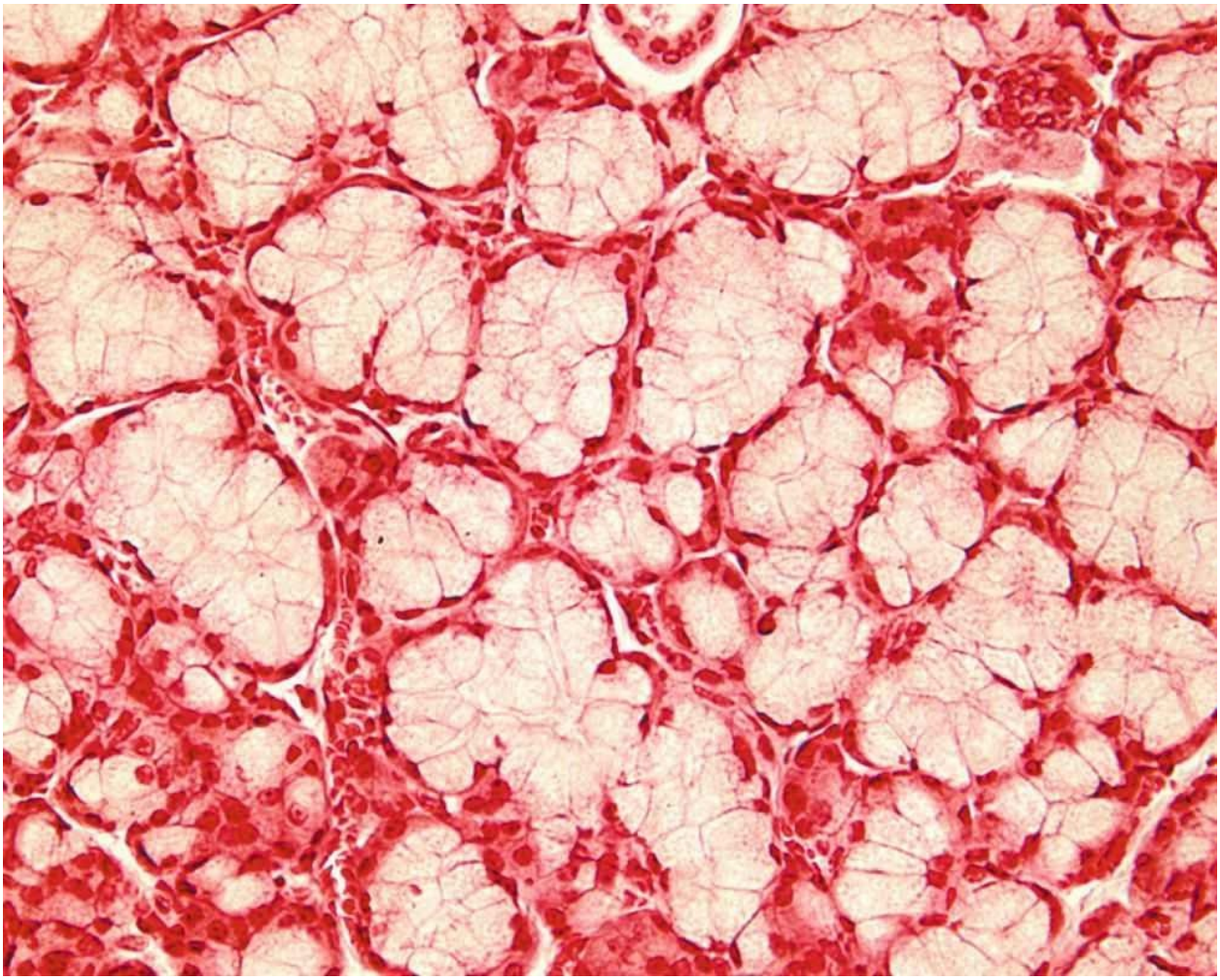

FIGURE A-20 The **sublingual gland** is composed mostly of mucous acini, some with a cap of serous demilunes.

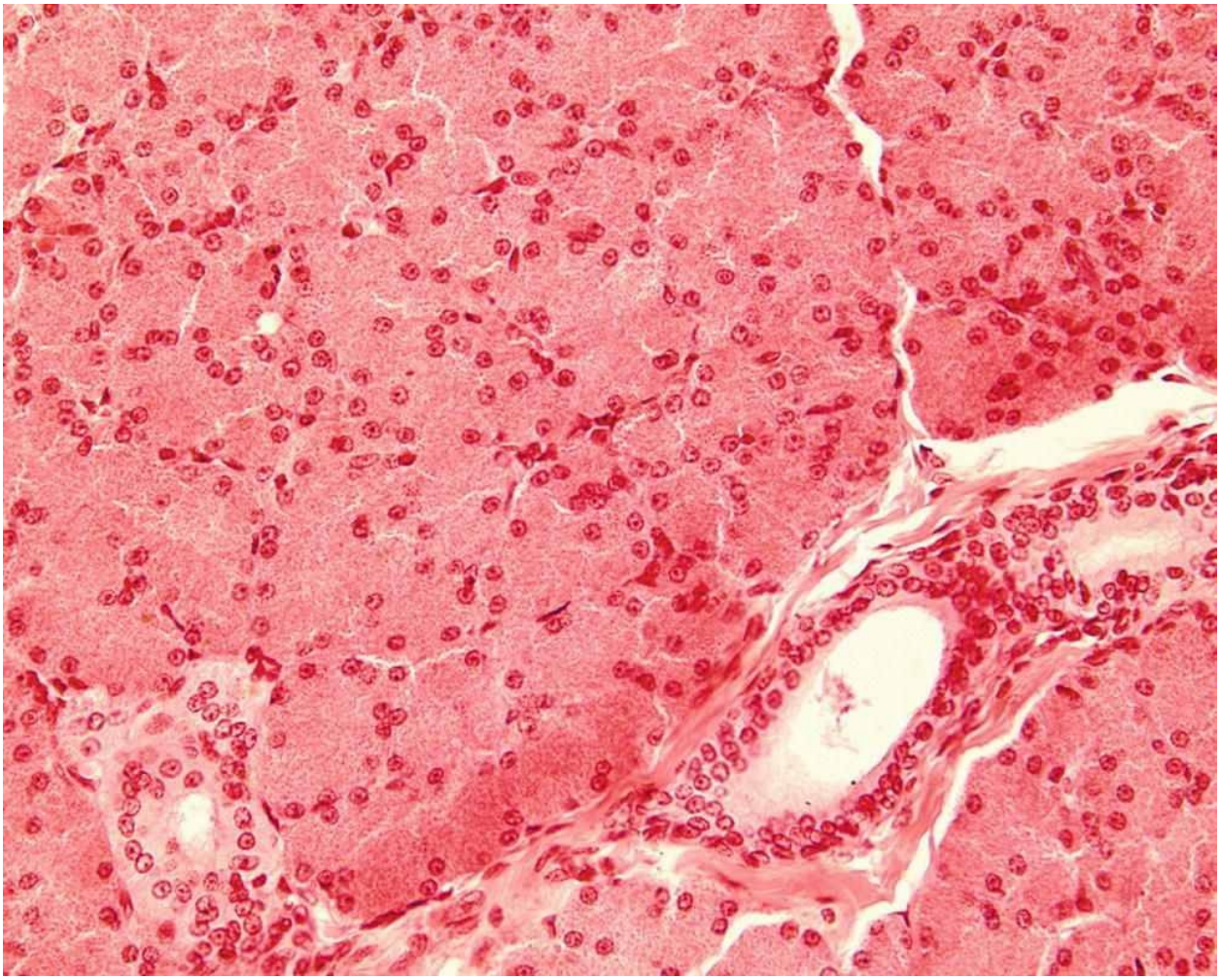

FIGURE A-21 The **parotid gland** is composed of completely serous alveoli, and the alveoli far outnumber the cross-sectional profiles of the ducts.

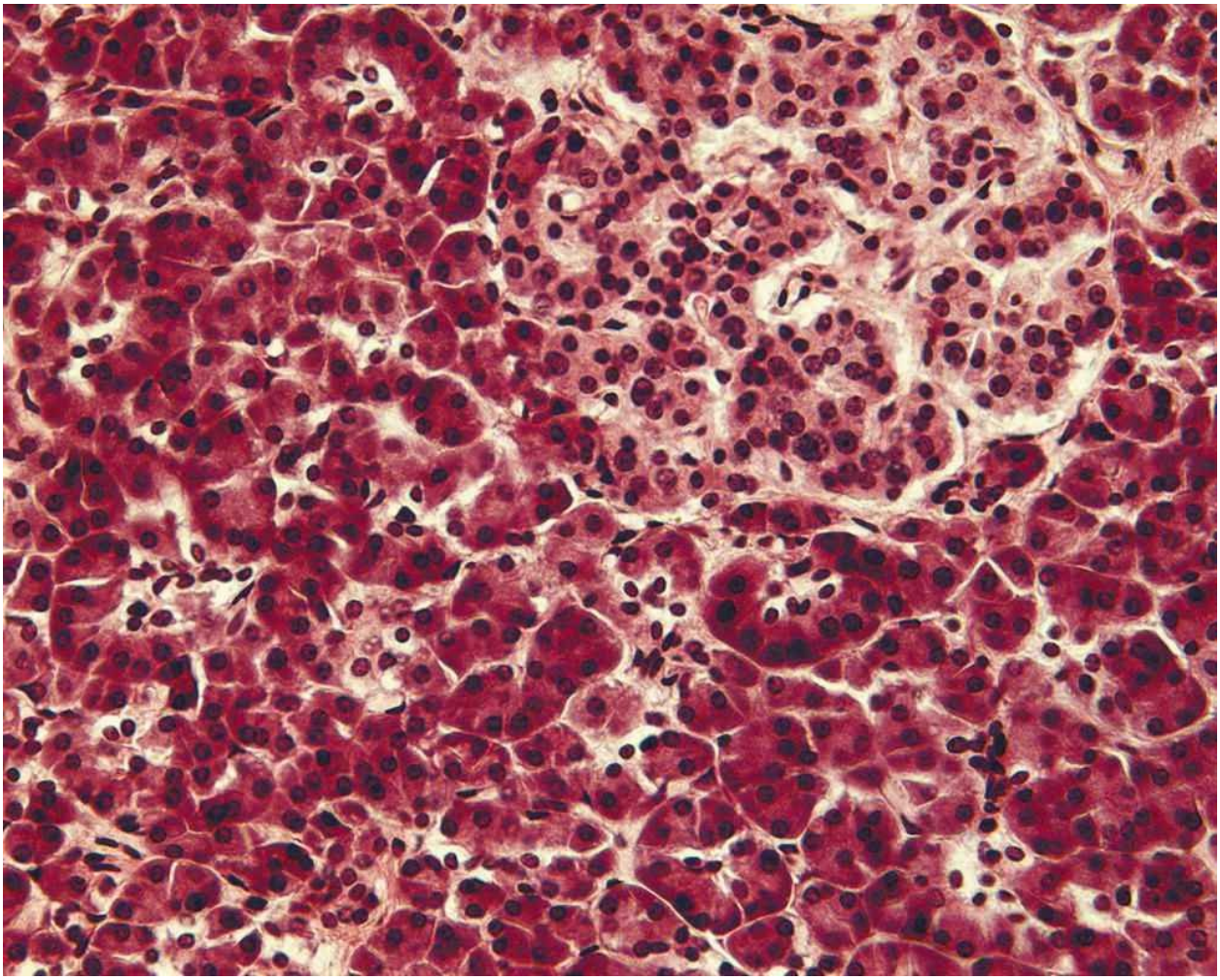

FIGURE A-22 The **pancreas** is both an exocrine gland and an endocrine gland (islets of Langerhans). The exocrine portion resembles the parotid gland, but the pancreatic acini possess centroacinal cells whose dense nuclei are clearly evident. The islets of Langerhans are very vascular, and their cells do not form acini.

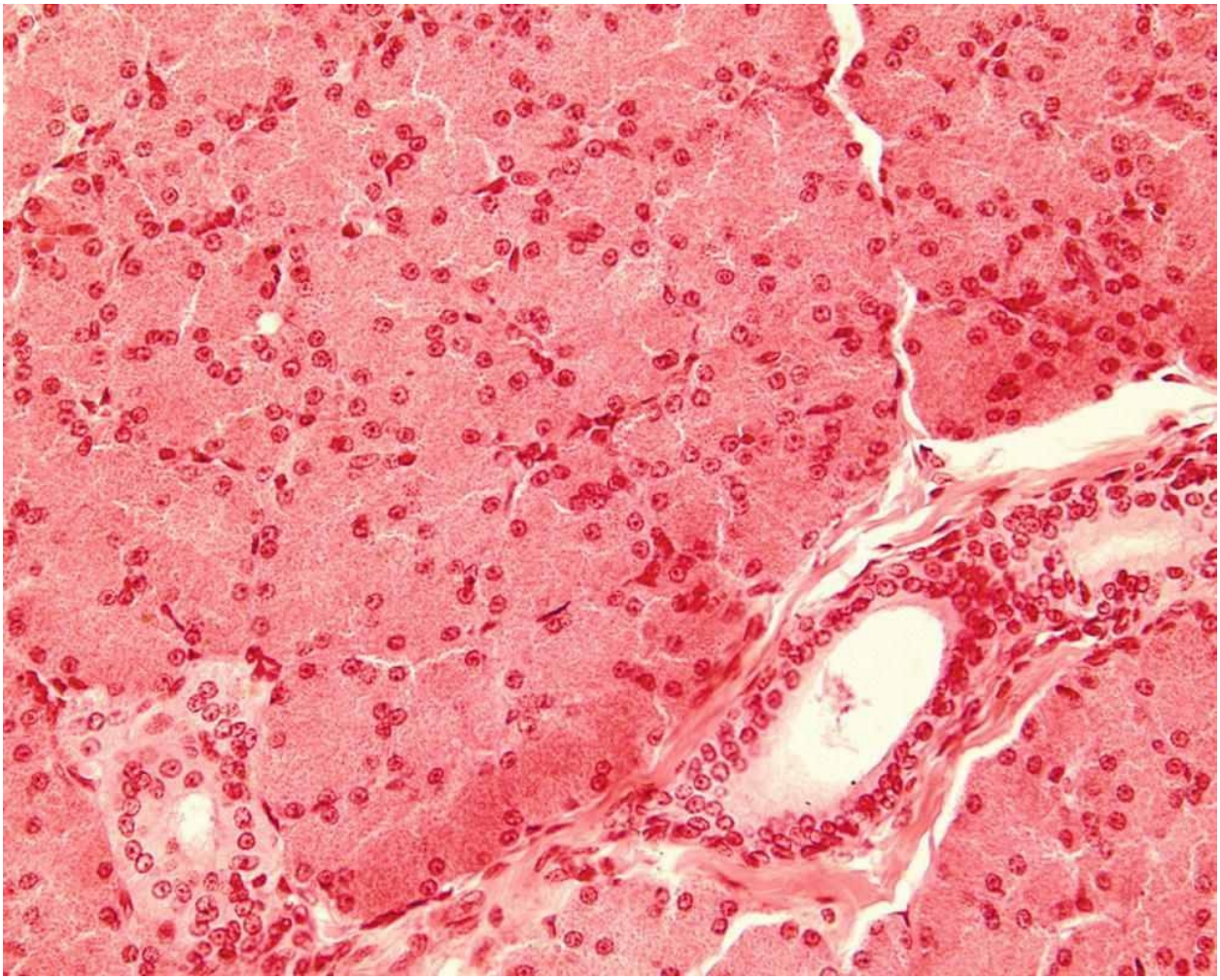

FIGURE A-23 The **parotid gland** is composed of completely serous alveoli, and the alveoli far outnumber the cross-sectional profiles of the ducts.

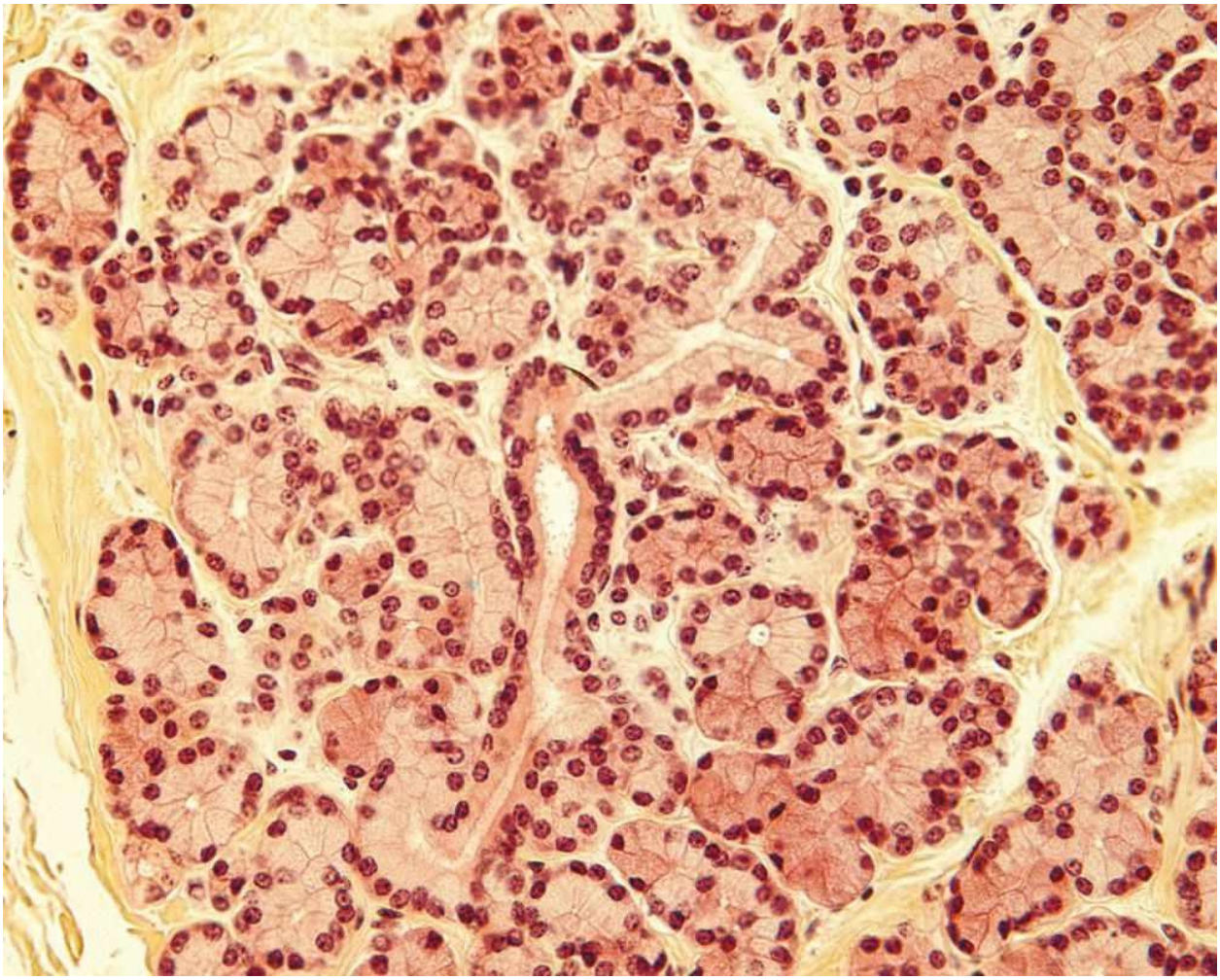

FIGURE A-24 The **lacrimal gland** is composed of serous acini whose lumina are larger than those of the parotid gland.

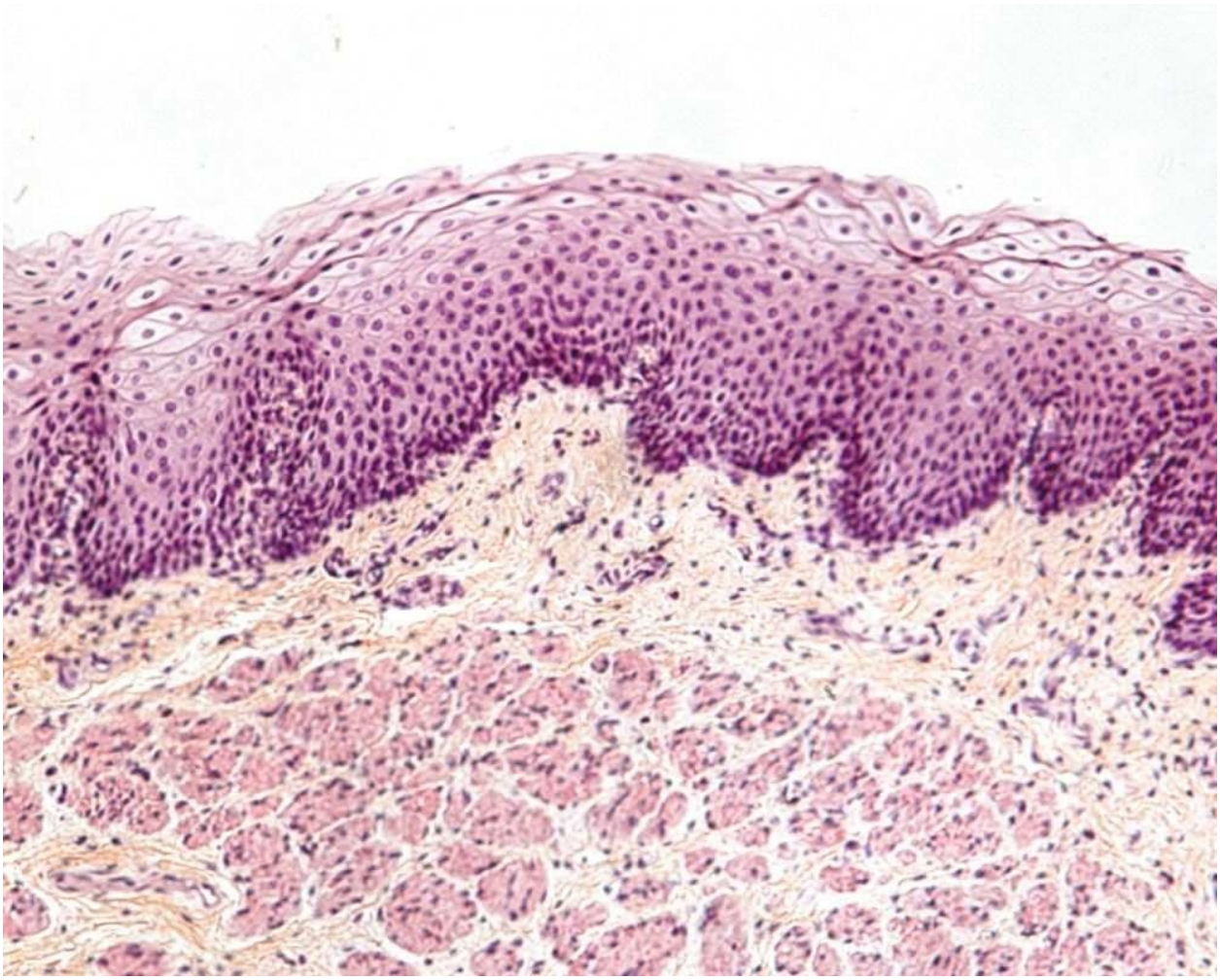

FIGURE A-25 The **esophagus** in the human is lined by a stratified squamous nonkeratinized epithelium, and its lamina propria does not display an abundance of lymphoid infiltration.

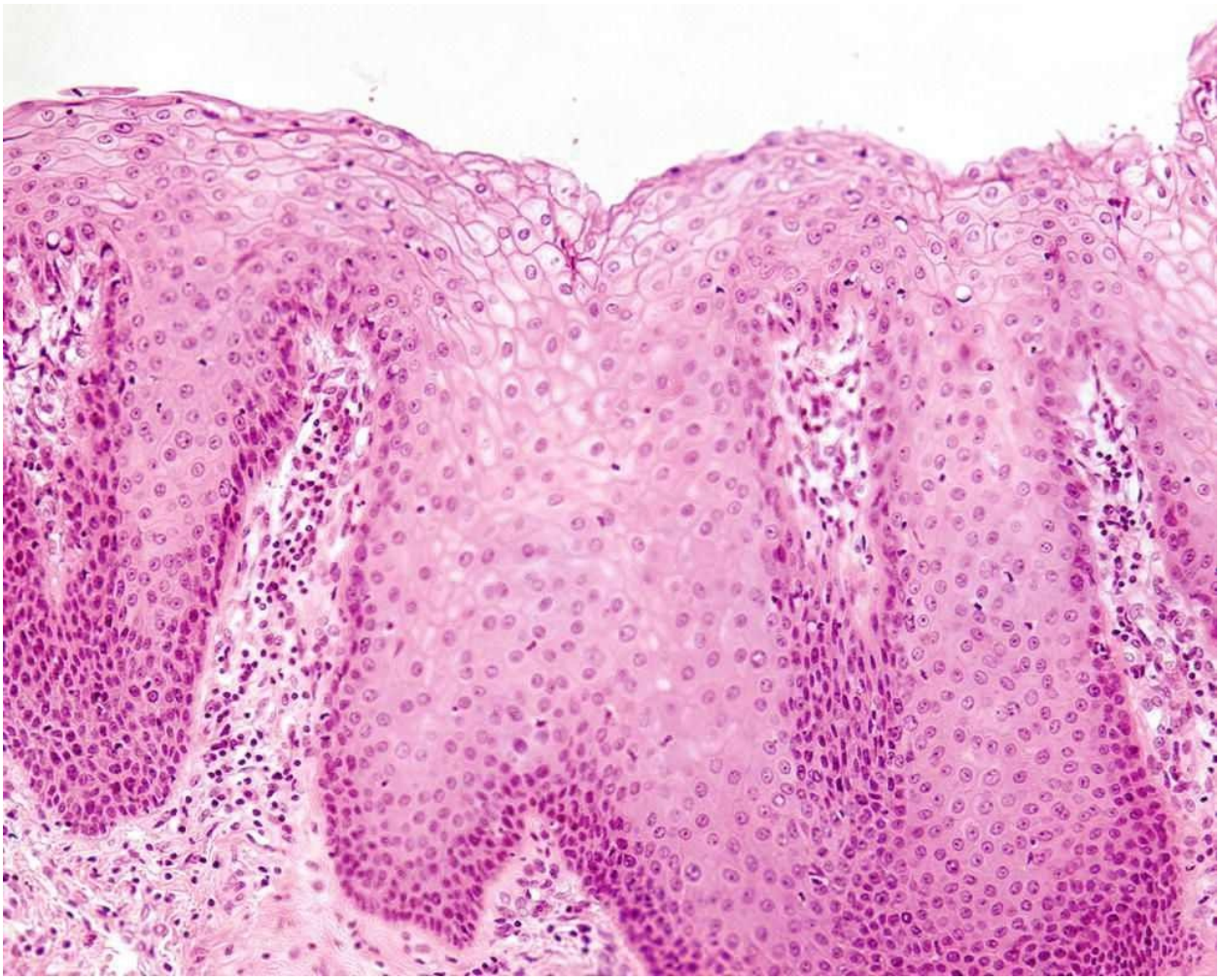

FIGURE A-26 The **vagina** is also lined by a nonkeratinized stratified squamous epithelium; however, it is thicker than that of the esophagus, and many of its cells appear vacuolated because much of their lipids and glycogen were extracted during histological preparation. The lamina propria of the vagina is richly endowed with lymphoid cells.

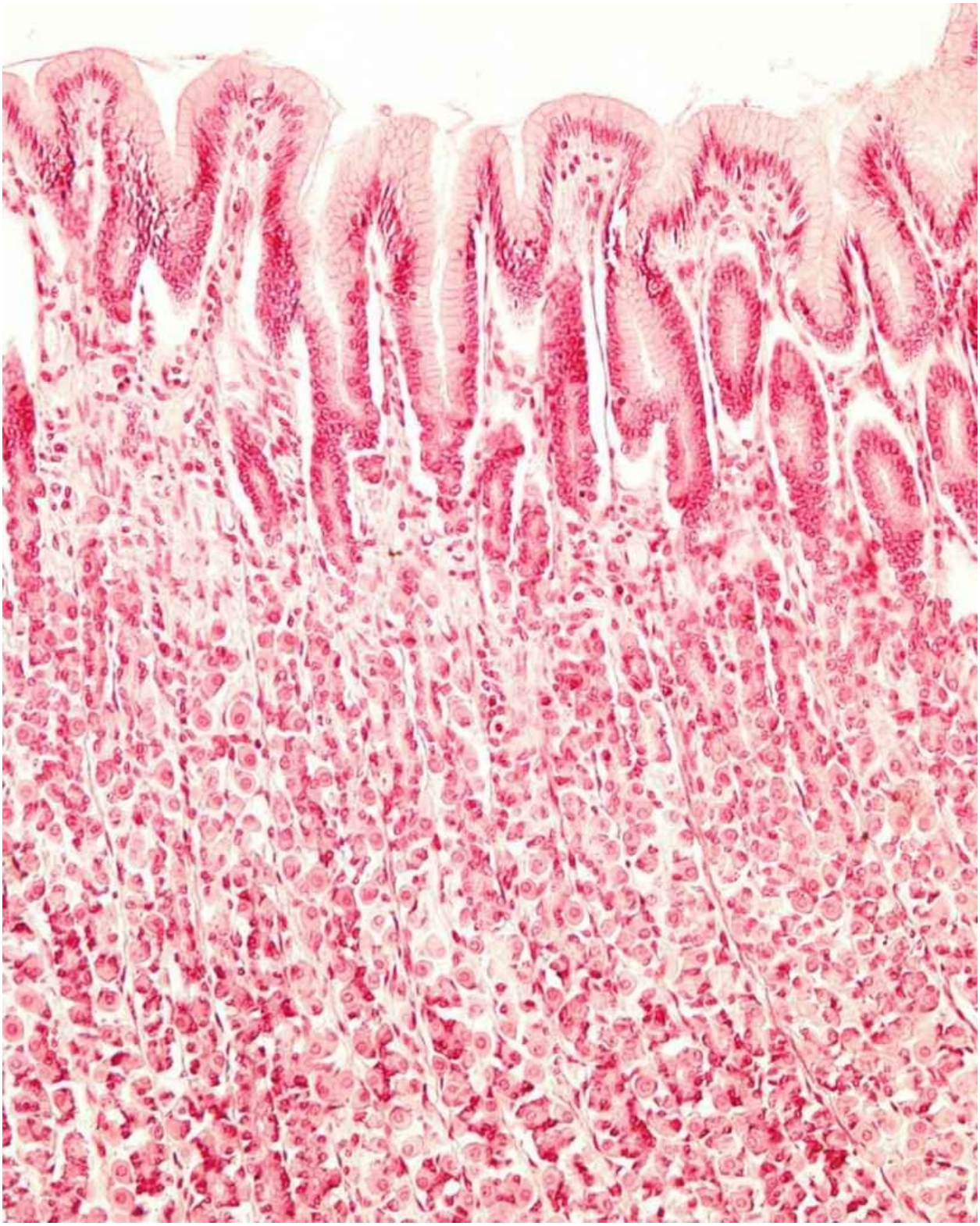

FIGURE A-27 The **fundic stomach** displays long, parallel gastric

glands and relatively shallow gastric pits. The gastric glands possess chief cells, parietal cells, diffuse neuroendocrine system cells, mucous neck cells, and stem cells.

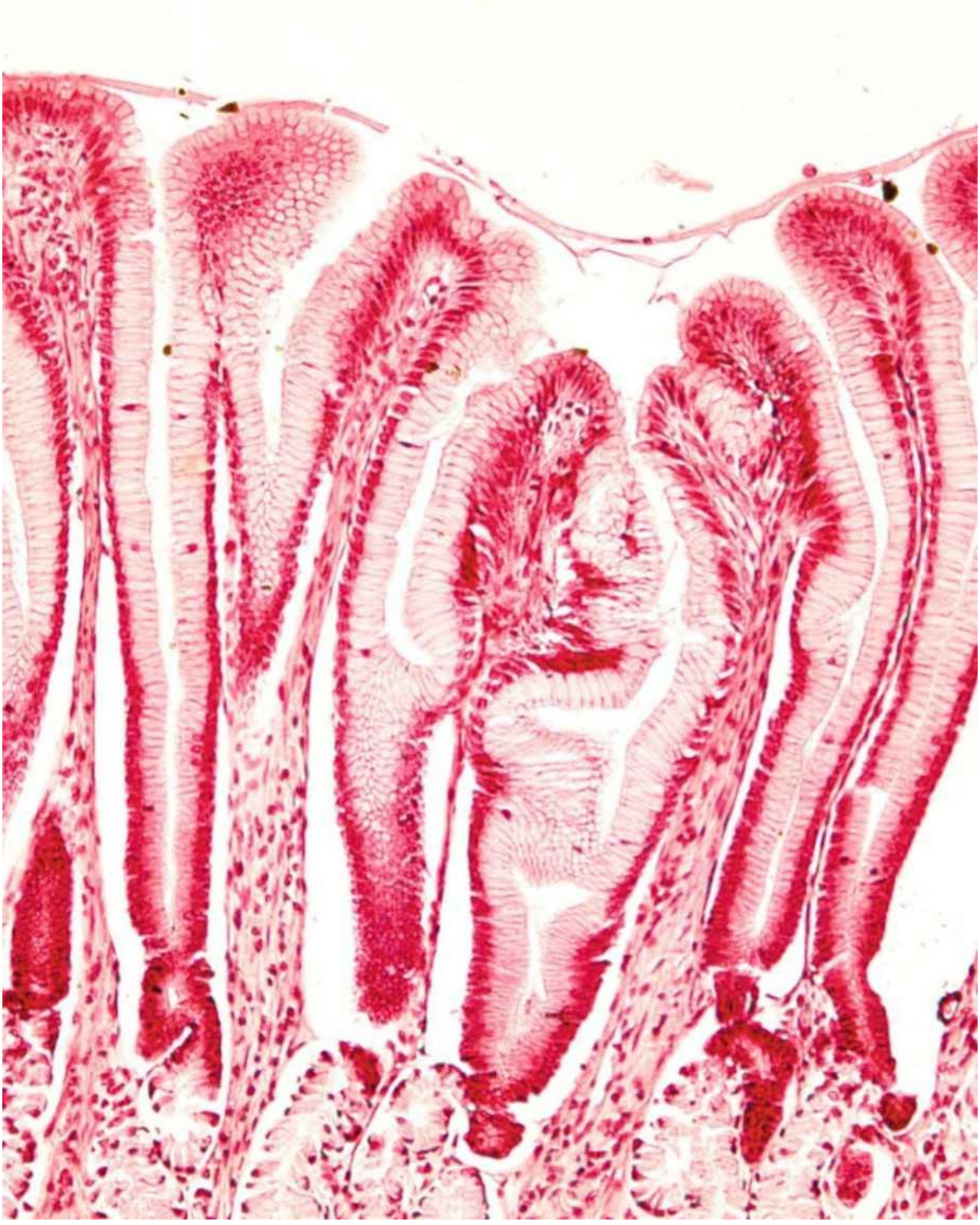

FIGURE A-28 The **pyloric stomach** has much deeper and

somewhat coiled gastric pits and coiled gastric glands that manufacture a mucous substance and have no chief cells and only a few parietal cells.

FIGURE A-29 The **duodenum** is characterized by blunt villi and

the presence of duodenal glands (Brunner's glands) in the submucosa.

FIGURE A-30 The **ileum** has longer, narrower villi and has

lymphoid elements, Peyer's patches, in the lamina propria.

FIGURE A-31 The **duodenum** is characterized by blunt villi and

the presence of duodenal glands (Brunner's glands) in the submucosa.

FIGURE A-32 The **jejunum** resembles both the duodenum and the

ileum but has neither duodenal glands in its submucosa nor lymphoid elements in its lamina propria.

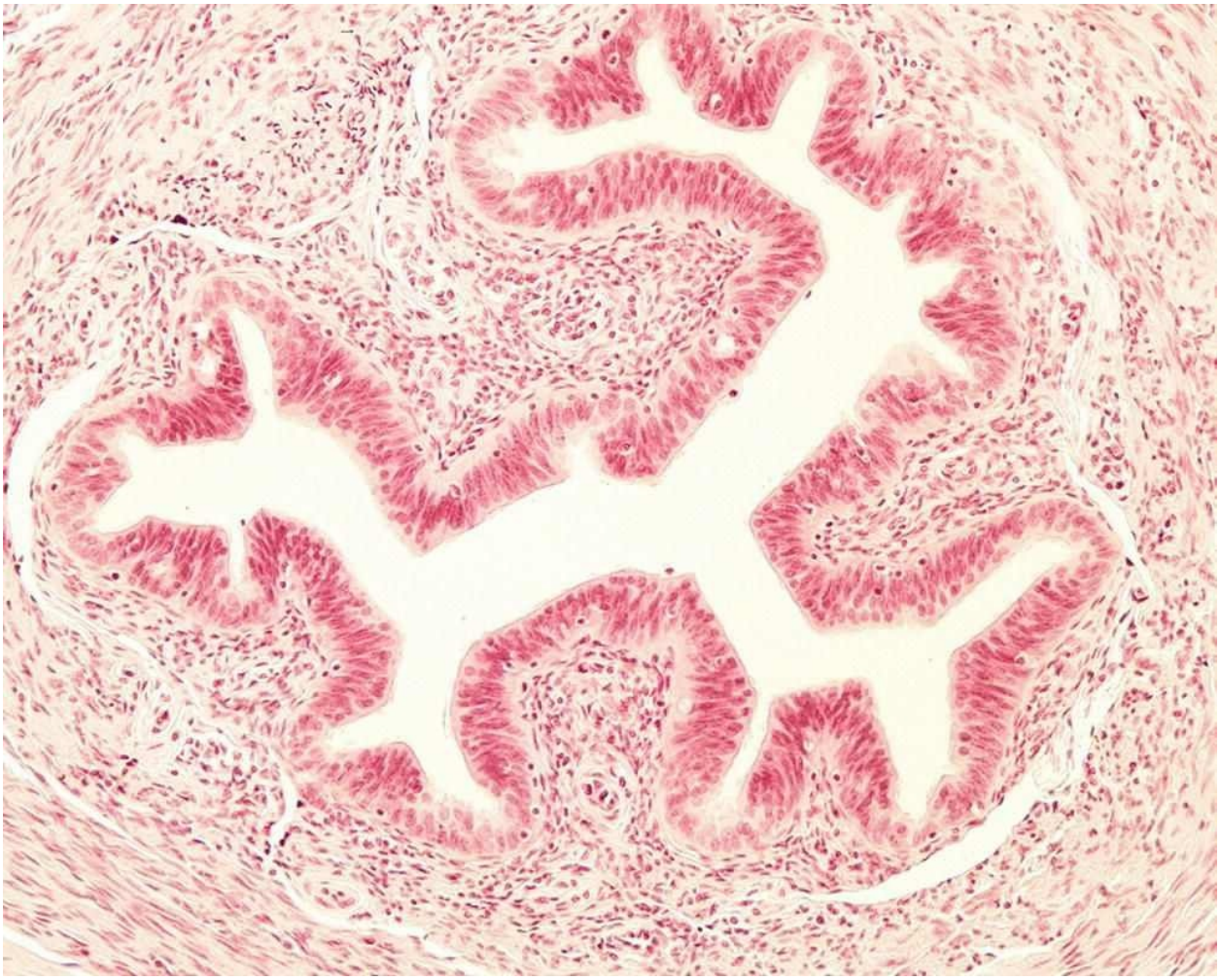

FIGURE A-33 The **oviduct** is lined by a simple columnar epithelium composed of peg cells and ciliated cells.

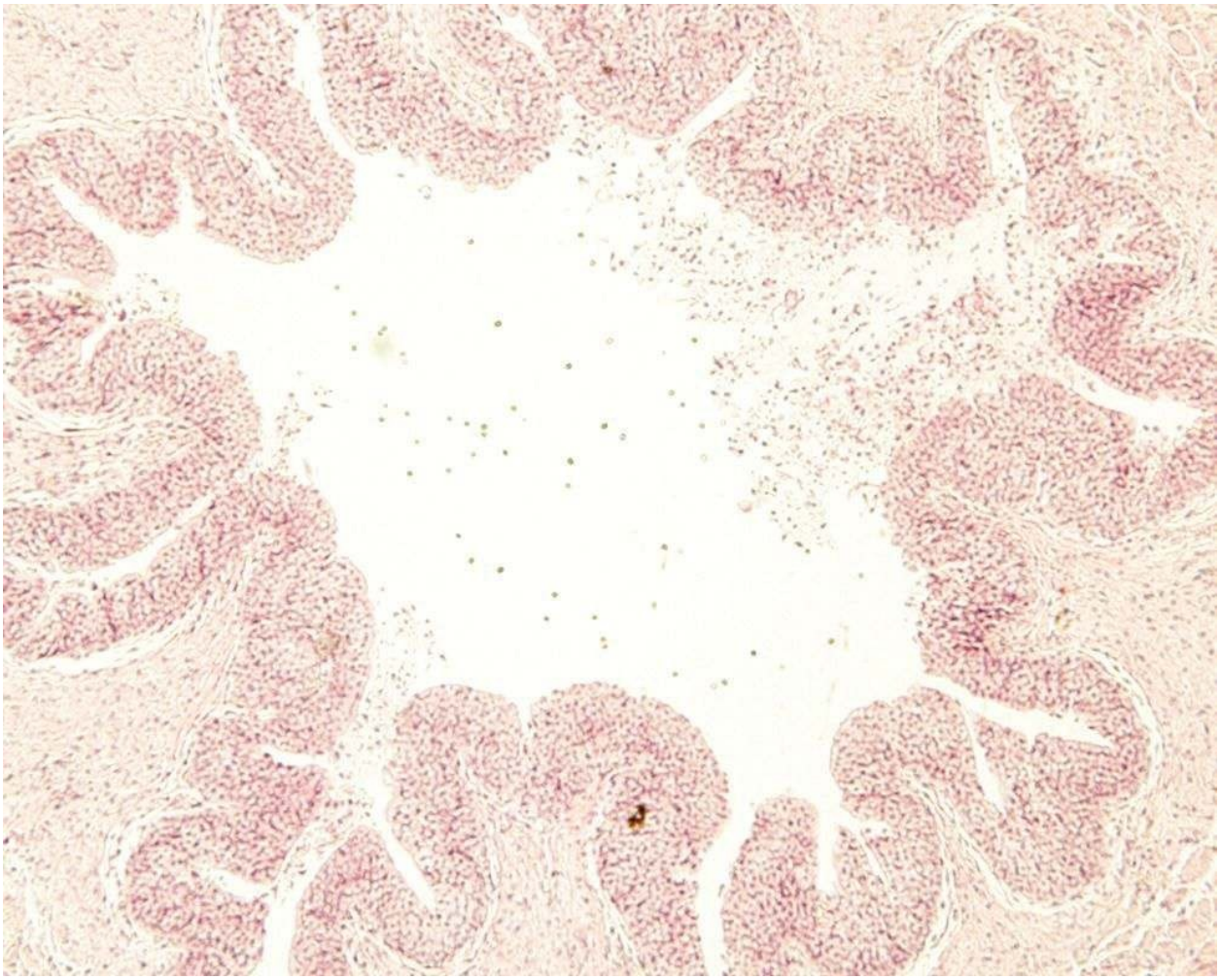

FIGURE A-34 The **ureter** is lined by a transitional epithelium.

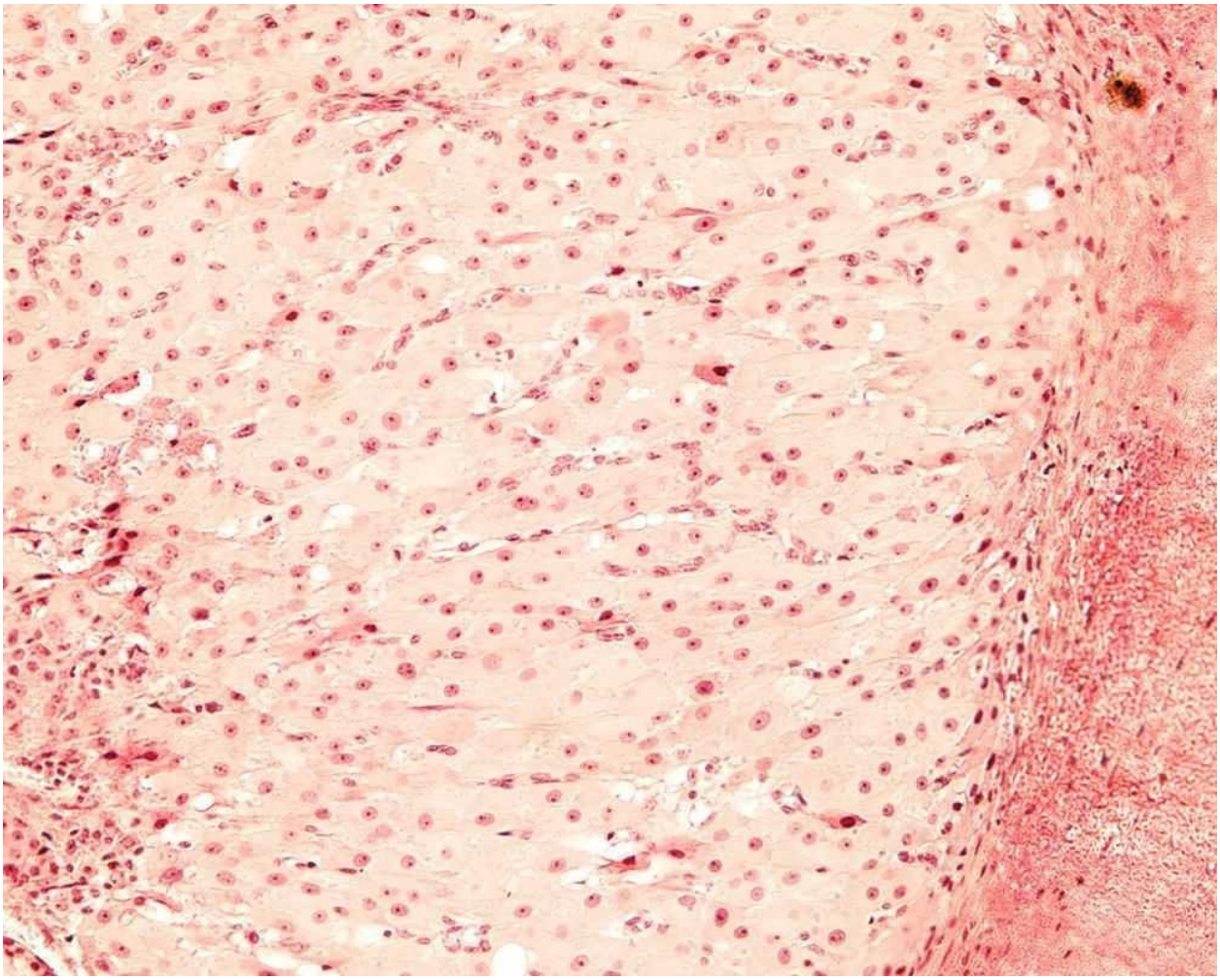

FIGURE A-35 The **corpus luteum** has two types of parenchymal cell, the larger granulosa lutein cells, arranged in cords, and the smaller, peripherally placed theca lutein cells.

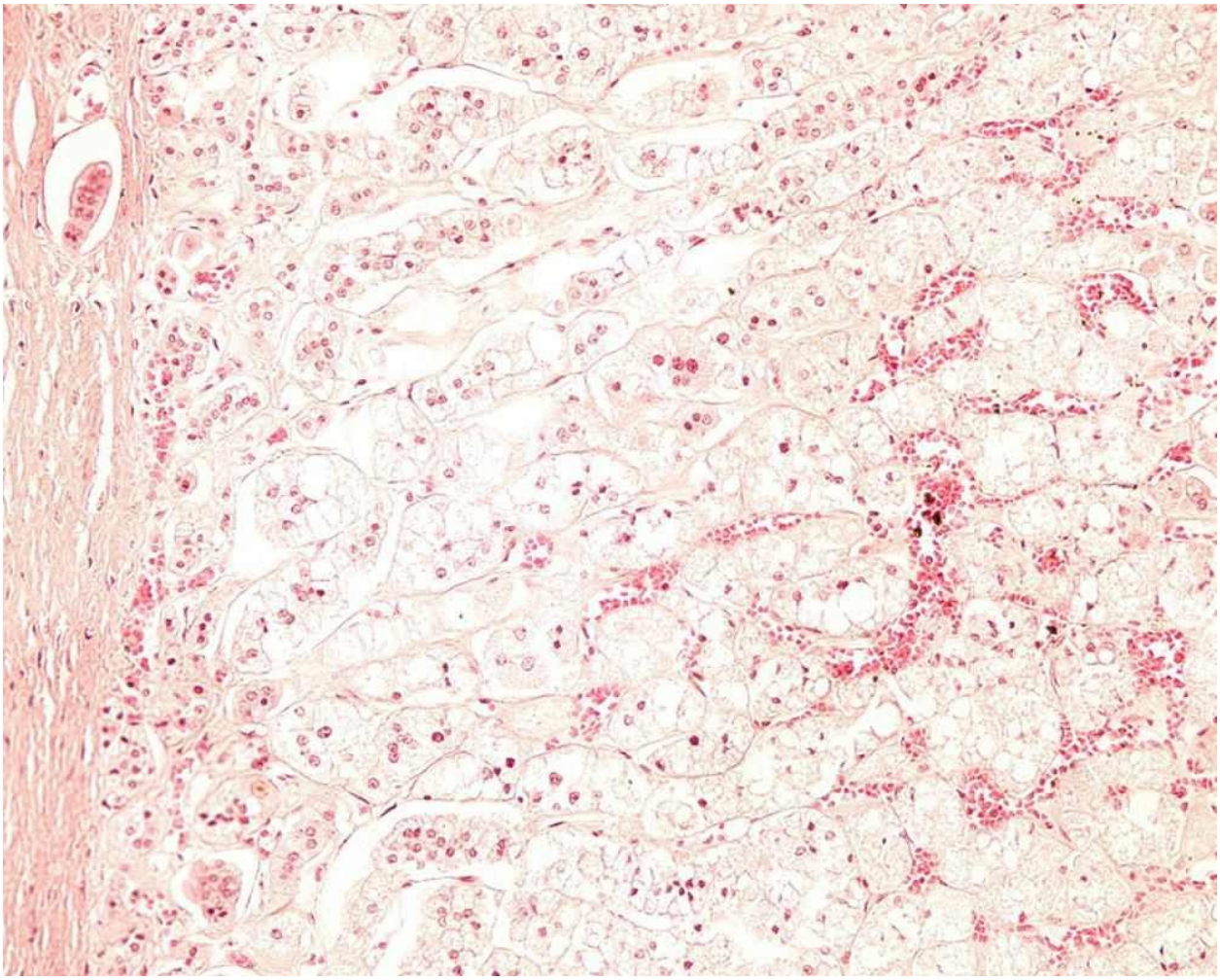

FIGURE A-36 The **suprarenal cortex (adrenal cortex)** has three regions, zona glomerulosa (just deep to the capsule), zona fasciculata (widest region just deep to the zona glomerulosa), and zona reticularis (not shown here but located between the zona fasciculata and the suprarenal medulla). Note that the cells of the zona fasciculata, known as spongiocytes, are arranged in parallel columns, whereas the granulosa lutein cells of the corpus luteum are arranged in cords.

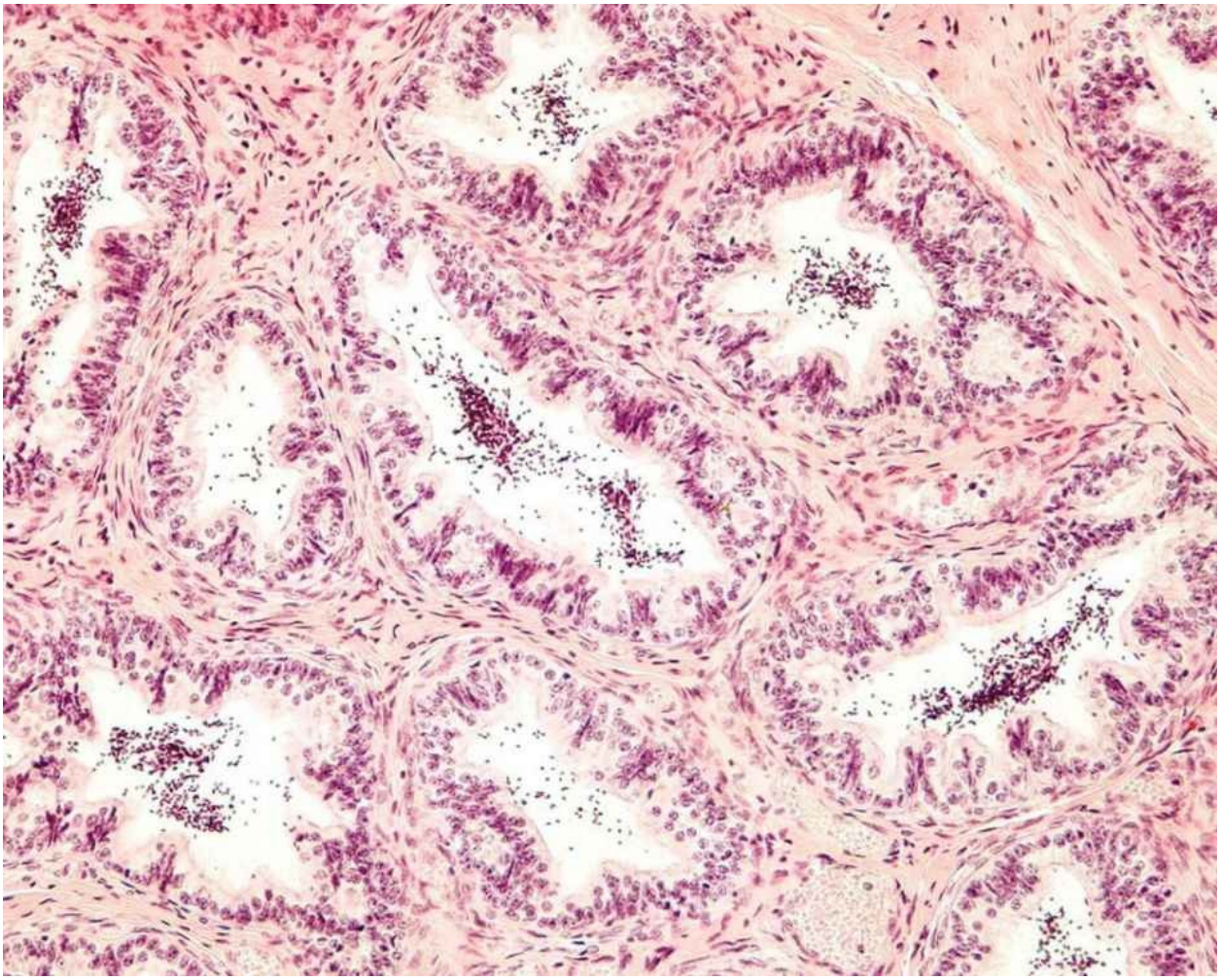

FIGURE A-37 The **ductuli efferentes** display a fluted (uneven) lumen because their lining is composed of patches of tall cells alternating with patches of short cells.

FIGURE A-38 The **ductus epididymis** has very regular lumina, because the principal cells of its pseudostratified epithelium are of uniform size.

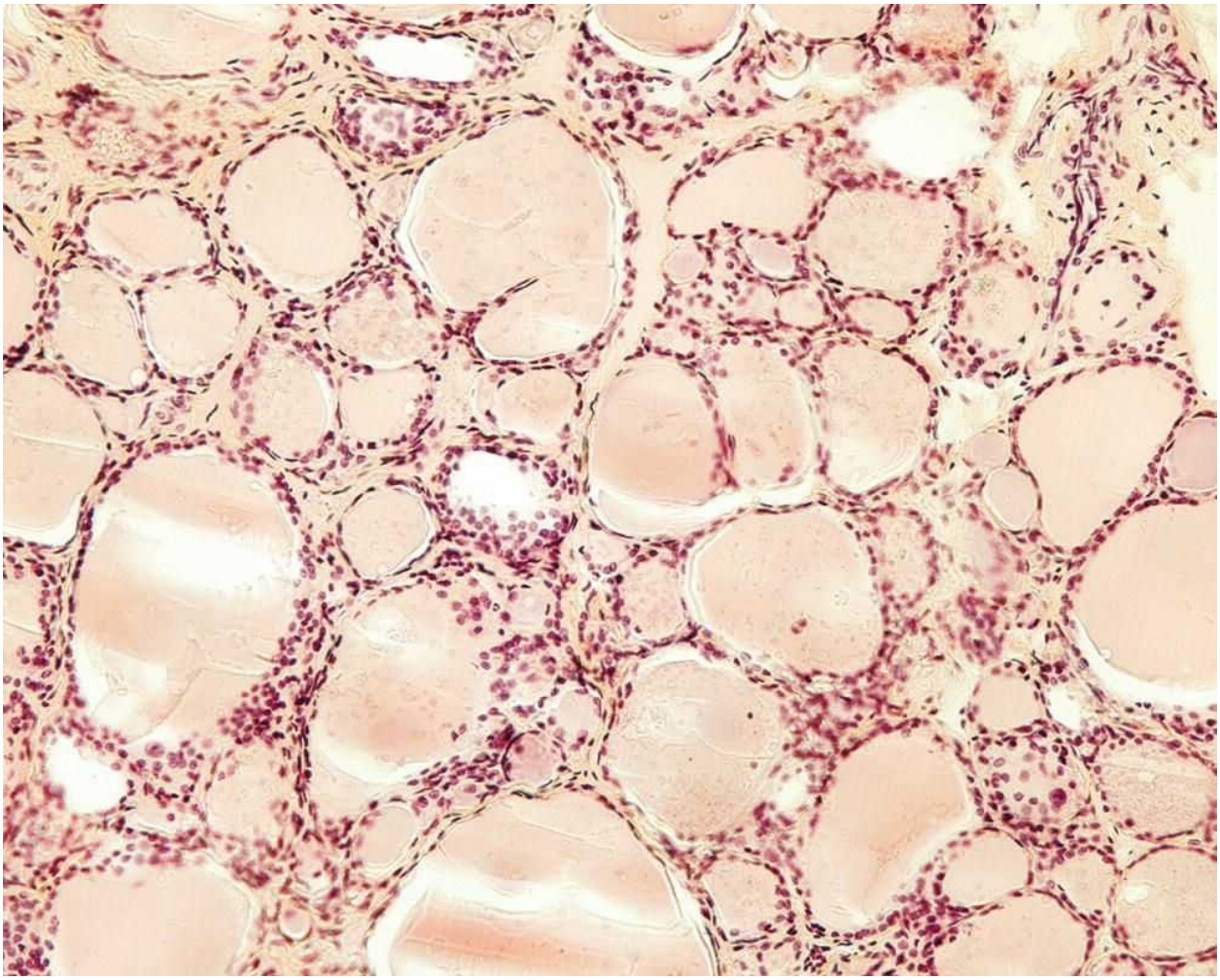

FIGURE A-39 The **thyroid gland** is composed of colloid-filled follicles that are not arranged in lobules. The thyroid gland has no ducts.

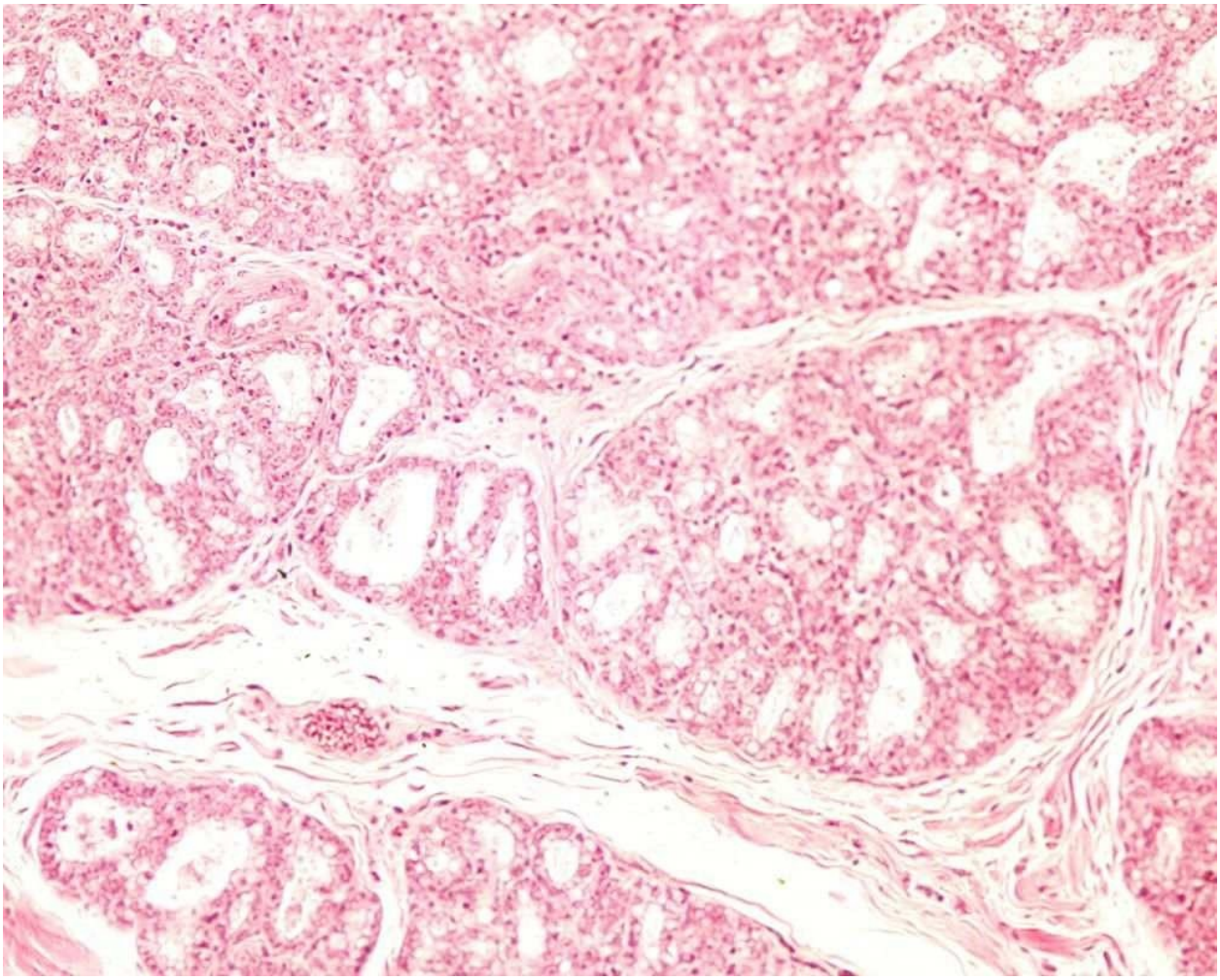

FIGURE A-40 The **lactating mammary gland** presents lobules whose alveoli display branching and contain milk and not colloid. Moreover, the mammary gland has a system of ducts that deliver the milk to the outside at the nipple.

INDEX

A

A band
A cells
A site
ABP. *See* Androgen binding protein
Absorptive cell
Accessional teeth
Accessory glands
  bulbourethral glands
  prostate gland
  seminal vesicles
Accessory pancreatic duct
Accessory structures, of eye
Acetylcholine
Acetylcholine receptors
Acetylcholine transferase
Acetylcholinesterase
Acid(s)
  fatty
  hexuronic
  hyaluronic
  ribonucleic
    messenger
    ribosomal
    synthesis of
    transfer
Acid maltase deficiency
Acid phosphatase
Acidic chyme
Acidophilic cells
Acidophils
Acinar cells
  pancreas
Acinar glands
Acinus
  pancreas
  serous
Acinus of Rappaport, liver
Acoustic nerve
Acoustic neuroma
Acromegaly
Acrosomal cap
Acrosomal granule
Acrosomal phase

Acrosomal vesicle
Acrosome
ACTH. *See* Adrenocorticotropic hormone
Actin
Actin filaments. *See* Microfilaments
Action potential
Active site
Active transport
Acute glomerulonephritis
Acute renal failure
Acute rheumatic fever
Adaptive immune system
ADCC. *See* Antibody-dependent cell-mediated cytotoxicity
Addison's disease
Adenocarcinoma of prostate
Adenohypophysis
Adenomyosis
Adenylate cyclase
ADH. *See* Antidiuretic hormone
Adherens junctions
Adipocytes (fat cells)
Adipokines
Adiponectin
Adipose cells
  parotid gland
  trachea
Adipose tissue
  brown
  of hypodermis
  of lymph node
  multilocular
  of suprarenal gland
  tongue
  unilocular
  white
Adluminal compartment
ADP
Adrenal cortex
Adrenocorticotropic hormone (ACTH)
Adventitia
  esophagus
  trachea
  ureter
  vagina
Adventitial reticular cells
Afferent arteriole
Afferent glomerular arteriole
  kidney
Afferent lymphatic vessels
Aggregans aggregate
Agranulocytes
Albumins

Alcian blue
Aldosterone
Alimentary canal
  food progress
  layers
  regions
All-or-none response
Alpha-actinin (α-actinin)
Alpha chains
Alpha-fetoprotein
Alveolar bone
  human central incisor roots
Alveolar bone proper
Alveolar capillary network
Alveolar crest fibers
Alveolar ducts
  bronchiole
  terminal bronchioles
Alveolar elastin network
Alveolar mucosa
Alveolar pore
Alveolar sac
Alveolus
  blood–air barrier
  bronchiole
  gingiva
  mammary gland
  periodontal ligament
  respiratory bronchioles
Alzheimer's disease
Amacrine cells
Ameloblasts
Amino acid derivatives
Amorphous ground substance
Ampulla
Ampulla of ductus deferens
Ampullae
Amylases
Anal canal
  anorectal junction
Anamnestic response
Anaphase
Anaphylactic shock
Anchoring fibers
Anchoring (primary) villi
Androgen-binding protein (ABP)
Androgen-producing endocrine cells
Androgens
Aneurysm
Angiogenesis
Anterior chamber
  iris

Anterior pituitary hormone release, control of
Anterior stromal
Anterograde transport
Antibiotic-associated colitis
Antibodies
Antibody-dependent cell-mediated cytotoxicity (ADCC)
Antidiuretic hormone (ADH)
Antidromic spread
Antigen(s)
  human leukocyte
  thymic-dependent
Antigen-presenting cells (APCs)
Antimüllerian hormone
Anus
Aorta
Aortic nodes
APCs. *See* Antigen-presenting cells
Apical foramen
Apocrine sweat glands
Apoptosis
Appendages
  arrector pili Muscle
  hair
  nail
  sebaceous glands
  sweat glands
Appendix
Apposition
APUD cells. *See also* Diffuse neuroendocrine system cells
Aqueous humor
Aqueous humor–forming ciliary processes
Arachnoid
Arborization dendritic
Arcuate arteries
Arcuate vessels
Areola
  mammary gland
Areolar connective tissues
Arrector pili muscle
  pacinian corpuscle
  thick skin
Arteria recta
Arteriolae rectae spuriae
  kidney
  renal medulla
  renal papilla
Arterioles
  connective tissue
  pulp
  sheathed
  splenic
  terminal

urinary bladder
Arteriovenous anastomoses
Artery(ies)
capsular
central
common carotid
conducting
distributing
elastic
inferior hypophyseal
muscular
penicillar
splenic
subclavian
superior hypophyseal
Arylalkylamine N-acetyltransferase (AANAT)
Ascending fibers
Ascending thick limb
Ascending thin limb
Astrocytes
fibrous
Atherosclerosis
ATP
ATPase activity
Atretic follicles, ovary
Atrioventricular bundle
Atrioventricular node (AV node)
Atrioventricular valves
Atrium
Attached gingiva
Attachment plaque
Auditory meatus, external
Auditory ossicles
Auditory tube
Auerbach's myenteric plexus
duodenum
Auricle
Autocrine hormones
Autonomic nervous system
Autophagolysosomes
Axial space
Axillary nodes
Axolemma
Axon(s)
myelinated
nonmyelinated
Axon hillock
Axoneme
Azurophilic granules

B

B cells

B lymphoblasts
B lymphocytes
B memory cells
Balanitis
Balanoposthitis
Band(s)
  A
  dark
  H
  I
  light
  M
  Z
Band (stab) cells
Barrier(s)
  blood-brain
  blood-thymus
Basal body
Basal cell(s)
  ductus epididymis
  eccrine sweat gland
  of epididymis
  of epithelium
  olfactory epithelium
  of sebaceous gland
  taste bud
  thick skin
  tongue
  trachea
Basal cell carcinoma
Basal compartment
Basal laminae
  blood–air barrier
  of capillaries
  kidney
  of nerves
Basal layer
  uterus
Basal membrane
  graafian follicle
  oviduct
Basal (basement) membrane
  of skin
  of spleen
Basal surfaces, of epithelium
Basale, stratum
  epidermis
Base, of goblet cell
Basement membrane. *See* also Basal membrane
  gallbladder
  graafian follicle
  oviduct

primary follicles
vagina
Basilar membrane
Basket cells
Basolateral surfaces, of epithelium
Basophil(s)
Basophil stab cells
Basophilic erythroblasts
Basophilic metamyelocyte
Basophilic myelocyte
B-cell prolymphocytic leukemia
αB-crystallin
Benign prostatic hypertrophy (BPH)
BFU-E
Bielschowsky's silver stain
Bile
Bile canaliculus
Bile ducts
liver
Bile pigment
Bilirubin glucuronide
Billroth, cords of
Binary fission
Bipolar cells
Bipolar neurons
Birbeck granules
Bladder
Bladder cancer
Blandin-Nuhn glands
Blastula
Blind spot
Blood
circulating
coagulation of
formed elements of
hemopoiesis
plasma
Blood cells
red (erythrocytes)
white (leukocytes)
Blood supply
pancreas
Blood vascular system
Blood vessels
of cardiac muscle
cardiac stomach
of cerebrum
circumvallate papilla
of connective tissue
duodenum
of endocardium
of epithelium

esophagus
eyelid
hard palate
of haversian canals
human central incisor roots
ileum
interalveolar septum
intraepithelial glands
jejunum
lung
of lymph nodes
olfactory area
ovary
of parathyroid gland
parotid gland
of perineurium
periodontal ligament
of pineal body
of pituitary gland
placenta
prostate gland
pulp
sclera
of spinal cord
of spleen
of suprarenal gland
of sympathetic ganglia
taste bud
testis
thick skin
of thymus
of thyroid gland
trachea
Blood–air barrier
Blood-brain barrier
therapeutic circumvention of
Blood-testis barrier
Blood-thymus barrier
Blue eye color
Body(ies)
cell
ciliary
dense
erectile
herring
lamellar
nerve cell
odland
pineal
postganglionic cell
pulmonary neuroepithelial
residual

tongue
vitreous
Boettcher cells
Bolus
Bond, peptide
Bone
calcified matrix
cancellous
compact
decalcified
cancellous
compact
hormonal influences on
mature
osteogenesis
of Paget's disease
primary
secondary
undecalcified compact ground
woven (primary)
Bone collar, subperiosteal
Bone marrow
red
white
yellow
Bone morphogenetic protein
Bone morphogenetic protein-2
Bone morphogenetic protein-4
Bony cochlea
inner ear
Bony crypt, tooth development
Bony labyrinth
of inner ear
Bony shelf
Bony socket
Border, brush
Border cells
Böttcher cells
Bowman's capsule
Bowman's glands
olfactory area
Bowman's membrane
cornea
Bowman's space
BP230
Bradykinin
Brain sand
Branch (tertiary) villi
Bridge tetrasaccharides
Bridges, intercellular
Broad ligament
oviduct

Bronchial asthma
Bronchiole
  lung
Bronchoconstriction
Bronchus-associated lymphoid tissue (BALT)
Brown adipose tissue
Brunner's glands
Brush border
  core of villus
Brush cells
Buds of alveoli, mammary gland
Bulb of penis
Bulbourethral glands
Bullous pemphigoid
Bundles
  atrioventricular
  of His
  neurovascular
Burkitt's lymphoma

C

C proteins
Ca^{2+} hyperpolarize
Ca^{2+}-calmodulin complex
Calcified cartilage
Calcitonin
Calcitriol
Calcium
Calcium channels
  voltage-gated
Calcium hydroxyapatite crystals
Calcium ions
Calcium pump
Caldesmon
Calmodulin
Calsequestrin
cAMP. *See* Cyclic adenosine monophosphate
CAMs. *See* Cell adhesion molecules
Canal(s)
  central
  Haversian
  Volkmann's
Canal of Schlemm
Canaliculi
  intercellular
  liver
Cancellous bone
  decalcified
Cancer
Cancers of kidney
Canine tooth

Capillary(ies)
  bronchiole
  cerebrum
  of choroid plexus
  continuous
  discontinuous
  of epithelium
  fenestrated
  interalveolar septum
  lung
  of muscles
  placenta
  sinusoidal
  somatic
  of spleen
  terminal arterial
  true
Capillary beds
Capillary loops
  thick skin
Capillary network
Capillary permeability
Capsular arteries
Capsular vein
Capsular vessels
Capsule(s)
  eccrine sweat gland
  of ganglia
  iris
  kidney
  of lingual tonsil
  liver
  of lymph node
  Meissner's
  of muscle spindle
    inner
    outer
  pacinian corpuscle
  of palatine tonsils
  of parathyroid gland
  parotid gland
  of pharyngeal tonsil
  of pineal body
  of pituitary gland
  of sebaceous gland
  of spleen
  of suprarenal gland
  testis
  of thymus
  of thyroid gland
Capsule cells
Carbohydrates

Carbonic acid
Carbonic anhydrase
Cardiac glands
Cardiac muscle cells
  longitudinal section
  transverse section
Cardiac skeleton
Cardiac stomach
  esophagogastric junction
Caries
Carrier proteins
Cartilage
  calcified
  degeneration
  elastic
  embryonic
  fibrocartilage
  hyaline
  intrapulmonary bronchi
  laryngeal
  types
Cartilage matrix
Cartilage plate
Cartilaginous tube
Catalase
Catalytic receptors
Cataract
Catecholamines
Catenins
Caveolae
Cavernous spaces
Cavernous urethra
C3b receptors
CCK. *See* Cholecystokinin
$CD4^+$
$CD8^+$
CD molecules. *See* Cluster of differentiation
CD4 molecules
Cell(s)
  acidophilic
  adipose
  adventitial reticular
  amacrine
  antigen-presenting
  B
  B memory
  basal
  basket
  basophil stab
  bipolar
  border
  of Böttcher

brush
capsule
cardiac muscle
chief
chondrogenic
chromaffin
ciliated
of circulating blood
of Claudius
clear
club
columnar
connective tissue
contractile
cuboidal
cytoplasm
dark
dendritic
  reticular
dust
effector
effector T
endothelial
eosinophil stab
ependymal
epithelial
epithelial reticular
epithelioid
fat
follicular
folliculostellate
ganglion (*See also* Ganglion cell)
goblet
golgi type II
granule
hair (*See* Hair cells)
of Hensen
horizontal
of immune system
intermediate
inverted
Kupffer
Langerhans
light
lymphoid
M
Martinotti
mast
memory B
memory T
Merkel
mesenchymal

mitral
modified ependymal
mucosal mast
mucous
Müller
multipolar
multipotent hemopoietic stem
myeloid
myoepithelial
natural killer
natural T killer
natural T reg
neuroepithelial
neuroglial
neurovascular
neutrophilic stab
null
olfactory
osteogenic
oxyphil
parafollicular
parenchymal
peg
phalangeal (*See* Phalangeal cells)
pigment
pillar (*See also* Pillar cells)
pinealocytes
pluripotent
pluripotent hemopoietic stem
postganglionic sympathetic ganglion
precursor
principal
progenitor
Purkinje
reticular
satellite
serous
skeletal muscle
stab
stellate
stem
supporting
sustentacular
T helper
T Reg
target
T_H
- T_H0
- T_H1
- T_H2

typical
unipolar

Cell adhesion molecules (CAMs)
Cell bodies of Müller
Cell bodies of multipolar neurons
Cell body
  motor
  multipolar
  neuron
Cell cycle
Cell-free zone
  pulp
Cell-mediated immune response
Cell-rich zone
  pulp
β cells
Cells of Boettcher
Cells of Claudius
Cells surface modifications
Cell-surface receptors
Cellularly mediated immune response
Cementoblasts
Cementocytes
Cementoenamel junction
Cementum
  human central incisor roots
  periodontal ligament
  teeth
  tooth
Central arteries
Central canal
Central channel
Central nervous system (CNS)
Central sheet
Central vein
Centrioles
Centroacinar cells
Cerebellar islands
Cerebellum
Cerebrospinal fluid (CSF)
Ceruminous glands
Cervical canal
Cervical loop
Cervix
CFU-E
CFU-GEMM
CFU-Ly
CFU-M
CFU-S
cGMP. *See* Cyclic guanosine monophosphate
Channels
  central
  potassium leak
  sodium

thoroughfare
voltage-gated calcium
Charge negative
Chemotactic agent, eosinophilic
Chief cells
fundic gland
fundic stomach
Chloride shift
Cholecystokinin
Cholera
Cholesterol
Chondroblasts
Chondrocytes
Chondrogenic cells
Chondrogenic layer
Chondroitin sulfate
Chondroitin 4-sulfate
Chondroitin 6-sulfate
Chondrosarcoma
Chordae tendineae
Choriocapillary layers
Chorionic plate
placenta
Chorionic (secondary) villi
Choroid
fovea centralis
retina
tunics of eye
Choroid layer
Choroid membrane
Choroid plexus
Choroid plexus epithelium
Chromaffin cells
Chromatin
Chromophils
Chromophobes
Chromosomes
Chronic cholecystitis
Chronic inflammation
Chronic pancreatitis
Chyle
Chylomicrons
Cigarette smoke
Cilia
hard palate
olfactory epithelium
oviduct
trachea
tracheal epithelium
Ciliary body
Ciliary crown
Ciliary epithelium

Ciliary glands
Ciliary muscles
Ciliary processes
Ciliated cell
  oviduct
  trachea
Ciliated cells
Ciliated columnar cells
Ciliated simple columnar
Cilium
Circular DNA
Circulating blood
Circulation
  closed
  open
Circulatory system
  arteries
  blood vascular system
  capillaries
  heart
  lymph vascular system
  veins
Circumvallate papilla
Circumvallate papillae
Cisternae
Citric acid
Clara cells (see club cells)
Classic lobule
Classical lobules
Clathrin-coated vesicles
Claudins
Claudius cells
Clear cells
Cleavage
Cleavage furrow
Cleft
  intraglandular
  synaptic
Clonal deletion
Clone
Club cell secretory protein
Club cells
  bronchiole
  respiratory bronchioles
  terminal bronchioles
Cluster of differentiation (CD)
CNS. *See* Central nervous System
Coagulation
Coarse fibrous sheath
Cochlea
Cochlear
Cochlear duct

inner ear
Cochlear nerve(s)
Cochlear nerve fibers
Codon
signal
start
Collagen
dark band
light band
synthesis of
type III
type IV
type VII
type XV
type XVIII
Collagen fiber
cornea
periodontal ligament
sclera
thick skin
Collagen fiber bundles
Collagen synthesis
Collecting tubules
kidney
renal medulla
Colloid
Colloid osmotic pressure
Colon
Columnar cells
colon
duodenum
uterus
Columnar epithelia
Common bile duct
Common carotid artery
Common pathway
Compactum, stratum
Compound cornified cell envelope
Compound tubuloacinar gland
Compound tubuloacinar (alveolar) mixed gland
Compound tubuloacinar (alveolar) mucous glands
Concentric lamellae
Condensing vesicles
Conducting artery
Conducting portion
Conductive hearing loss
Cones
fovea centralis
lamina of
Conjunctiva
Connective tissue
cells of

collagenous
corpus luteum
dense
irregular
regular
dense irregular collagenous
duodenum
elastic
embryonic
endoneurial
extracellular matrix
fundic gland
fundic stomach
gallbladder
hair
hard palate
intraepithelial glands
loose
lymphatic nodules
mammary gland
mesenchymal
mucous
muscles
oviduct
pancreas
parathyroid gland
parotid gland
perineurium
pituitary gland
pyloric gland
reticular
seminal vesicle
septa, sublingual gland
specialized zone of
subendothelial
subepithelial
sublingual gland
taste bud
thick skin
thyroid gland
tongue
trachea
types of
ureter
Connective tissue core
Connective tissue elements
Connective tissue papillae
Connective tissue sheath
Connexins
Connexons
Constitutive secretion
Continuous capillaries

Contractile cells
Contractile elements
Contraction
Copulation
Cords
  medullary
  pulp
Cornea
Corneal endothelium
Corneal epithelium
Corneoscleral layer
Corneum, stratum
Cornified cell envelope
Corona radiata
Coronal dentin
Corpora arenacea
Corpora cavernosa
Corpus albicans
Corpus cavernosum
Corpus cavernosum urethrae
Corpus luteum
Corpus spongiosum
Corpuscles
  Hassall's
  Meissner's
  Pacinian
  thymic
Cortex
  cerebellum
  cerebrum
  hair
  kidney
  lymph nodes
  ovary
  suprarenal gland
Cortical labyrinth
Cortical nephrons
Cortical sinus
Corticosterone
Cortisol
Costameres
Countercurrent exchange system
Countercurrent multiplier system
Counterstain
Coverslip
Cowper's gland
Cramps, muscle
Crest
  gingiva
Crest of the alveolus
C-rings
Crista

Cristae ampullaris
Crohn's disease
Cross-banding
Crypt(s)
  primary
  secondary
  tonsillar
Crypt of Lieberkühn
  anorectal junction
  appendix
  colon
  duodenum
  ileum
  jejunum
Cryptorchidism
CSF. *See* Cerebrospinal fluid
Cuboidal cells
Cuboidal endothelium
Cuboidal follicular cells
Cuboidal-to-columnar cells
Cumulus oophorus
Cupula
Cuticle
Cuticle of hair
Cycles of seminiferous epithelium
Cyclic adenosine monophosphate (cAMP)
Cyclic guanosine monophosphate (cGMP)
Cyclins
Cysteinyl dopa
Cystic fibrosis
Cystic fibrosis transmembrane conductance regulator (CFTR)
Cytoplasm
Cytoplasmic densities
Cytoskeleton
Cytotoxic T lymphocytes

D

D-amino acid oxidase
D cells
Dark bands
Dark cells
Dark type A spermatogonia
Decalcified compact bone
Decidua basalis
Decidual cells
Deciduous teeth
Defensin
Dehydration
Delayed-type hypersensitivity response
Demilunes,serous
Dendrites
Dendritic aborization

Dendritic cells
Dendritic tree
Dense bodies
Dense collagenous connective tissue
Dense irregular connective tissue
Dense lymphoid tissue
Dense regular connective tissue
Dental lamina
Dental papilla
Dental sac
Dentin
  human central incisor roots
  teeth
  tooth
Dentin matrix
Dentinal tubules
Dentinoenamel junction
Dentogingival
Dentoperiosteal fibers
Deoxyribonucleic acid (DNA)
Depolarization
Dermal papillae
Dermal ridges
Dermatan sulfate
Dermis
  fingernail
  lip
Descemet's membrane
Descending fibers
Desmin
Desmocollins
Desmogleins
Desmoplakins
Desmosine crosslinks
Desmosomal
Destruction of alveolar walls
Detached retina
Detoxification
DHSR. *See* Dihydropyridine-sensiuve receptors
Diabetes insipidus
Diabetes mellitus
Diabetic glomerulosclerosis
Diapedesis
Dietary iodine
Diffuse lymphoid tissue
Diffuse neuroendocrine system (DNES) cells, 269
  colon
  duodenum
  jejunum
Diffusion
  facilitated
  simple

DiGeorge's syndrome
Digestion
Digestive system
  absorption
  esophagus
  feces composition
  gallbladder
  gut-associated lymphoid tissue
  large intestine
  liver
  major salivary glands
  mucosa
  muscularis externa
  odontogenesis
  oral cavity and oral mucosa
  palate
  pancreas
  salivary glands
  serosa
  small intestine
  stomach
  submucosa
  teeth
  tongue
  tonsils
Digestive tract
Dihydropyridine-sensiuve receptors (DHSR)
Dihydrotestosterone
Diiodinated tyrosine (DIT)
Dilatator pupillae muscles
Dilator muscles
Dipalmitoylphosphatidylcholine
Dipeptidases
Dipeptide
Diploid cells
Disaccharidases
Disc(s)
  intercalated
  M
  Z
Discontinuous capillaries
Distal convoluted tubules
Distal phalanx
Distal tubules
DLX-1
DLX-2
DNA. *See* Deoxyribonucleic acid
Docking protein
Domains electrochemical
Dome-shaped cells
Dopamine
Dorsal horn

Dorsal root
Dorsal root ganglion (DRG)
Dorsal surface
Dua layer
Duchenne's muscular dystrophy
Duct(s)
  cochlear
  of exocrine gland
  of glands
  ejaculatory
  genital
  lymphatic
  mammary gland
  parotid gland
  of sebaceous gland
  semicircular
  of seromucous glands
  sublingual gland
  of submandibular gland
  of sweat gland
  thoracic
Duct of tarsal gland
Ductus deferens
Ducts of bellini
Ductuli efferentes
Ductus deferens
Ductus epididymis
Duodenal glands. *See* Brunner's glands
Duodenum
Dura mater
Dust cells
  interalveolar septum
  lung
Dynein
Dystroglycans

E

E-cadherins
E-selectins
E site
Ear
  external
  histophysiology
  inner
  middle
  sense of hearing
  vestibular apparatus
Ear drum. *See* Tympanic membrane
Early maturation phase
Eccrine sweat glands
  basal cells
  secretory portion

Edema
Effector T cells
Efferent arteriole
Efferent glomerular arterioles
Ejaculation
Ejaculatory duct
Elastic arteries
Elastic cartilage
Elastic connective tissue
Elastic fibers
Elastic laminae
Elastic membranes
Elastin
Electrochemical domains
Electron transport chain
Eleidin
Elementary particles
Embedding
Embryonic cartilage
Embryonic connective tissue
Emphysema
Enamel
Enamel space
Enamel tufts
Encapsulated lymphoid tissue
Encapsulated organs
Enclosed regions, seminal vesicle
End foot
End piece
End plates, motor
Endocardium
Endocrine cells, androgen–producing
Endocrine glands
Endocrine hormones
Endocrine pancreas
Endocrine system
  nonsteroid-based hormones
  parathyroid gland
  pineal body
  pituitary gland
  steroid-based hormones
  suprarenal glands
  thyroid gland
Endocytic vesicle, clathrin-coated
Endocytosis
  receptor-mediated
Endolymph, resorption of
Endolymphatic duct
Endolymphatic sac
Endolymph-filled cochlear duct
Endolysosome
Endometrial carcinoma

Endometrial changes
Endometriosis
Endometrium
Endomysium
Endoneurium
Endoplasmic reticulum
  rough
  smooth
β-endorphin
Endosome
Endosteum
Endothelia
Endothelial cell
  of arteriole
  blood–air barrier
  of capillaries
  lymph nodes
  of spleen
Endothelial cell nucleus
Endothelial lining
Endothelial nuclei
Endothelial vessels, high
Endothelins
Endothelium
  cuboidal
  sinusoidal
  vascular
Entactin
Enteric nervous system
Enteroendocrinc cells. *See* Diffuse neuroendocrine system (DNES) cells
Enzymes
  hydrolytic
  lysosomal
  oxidative
Eosin
Eosinophilic metamyelocyte
Eosinophilic stab cells
Eosinophils
Ependymal cells
  modified
Epicardium
Epidermal growth factor (EGF)
Epidermal ridges
Epidermis
  mammary gland
  nonkeratinocytes
  thick skin
Epididymis
Epiglottis
Epimysium
Epinephrine medulla
Epineurium

Epiphyseal plate
Epiphysis
Episcleral tissue
  sclera
Epithelial cells
  mammary gland
  reticular
  uterus
Epithelial junction
Epithelial lining
Epithelial membrane
Epithelial reticular cells
Epithelial ridges
Epithelial transmigration
Epithelioid cells
Epithelium
  abdominal
  alveolar duct
  apical surface modifications
  appendix
  basolateral surface modifications
  of bladder
  bronchiole
  choroid plexus
  ciliary
  ciliary body
  classification of
  colon
  columnar
  cornea
  corneal
  cuboidal
  ductus deferens
  ductus epididymis
  duodenal
  esophagus
  follicle-associated
  gallbladder
  hard palate
  inner nonpigmented
  intrapulmonary bronchus
  keratinized
  lens
  lingual tonsils
  lip
  membranes of
  nonkeratinized
  outer pigmented
  oviduct
  parakeratinized
  pharyngeal tonsils
  prostate gland

pseudostratified
ciliated columnar
columnar
pseudostratified-to-stratified column
pyloric gland
rete testis
sclera
seminal vesicle
seminiferous
simple
simple columnar
simple squamous
small intestine
squamous
stomach
stratified
stratified columnar
stratified cuboidal
stratified squamous
keratinized
nonkeratinized
terminal bronchioles
tongue
trachea
transitional
ureter
urethra
uterus
vagina
Epithelium of gingiva
Epitopes
Eponychium
Erbin
Erectile bodies
Erectile tissue
Erection
Eruption
Erythema multiforme
Erythroblasts
basophilic
orthochromatophilic
polychromatophilic
Erythrocyte
Erythrocyte development
Erythrocytic series
Erythropoiesis
Erythropoietin
Esophageal glands
Esophageal glands proper
Esophageal lumen
Esophagus
esophagogastric junction

trachea
Esterifying vitamin A
Eumelanin
Eustachian tube
Excitatory synapse
Excretory duct
Exocrine
Exocrine glands
multicellular
unicellular
Exocrine pancreas
Exocrine secretion
External auditory meatus
External circumferential lamellae
External ear
External elastic lamina
External granular layer
External lamina
External limiting membrane
fovea centralis
pars optica
External mesaxon
External pyramidal layer
External respiration
External root sheath
hair
thick skin
External surface
Exteroceptors
Extracellular fluid
Extracellular materials, of connective tissue
Extracellular matrix
Extrapulmonary bronchi
Extrapulmonary region
Extrarenal excretory passages
Extrarenal passages
Extrinsic pathways
Extrinsic skeletal muscles
Eye
accessory structures
color of
cones
corneoscleral layer
eyeball
eyelid
fibrous tunic
fovea centralis
histophysiology
impulse generation and transmission in retina
lacrimal gland
lens
melanopsin-containing ganglion cells

optic disc
retina layer
retinal tunic
rods
tunics of
vascular tunic
Eye color
Eyeball
Eyelashes
Eyelids

F

F actin
Facilitated diffusion
Factor VIIa
Factor VIII
Factor Xa
Fallopian tube
Fasciculus
Fascin
Fat cells
Fat droplets
Fat-storing cells
Fatty acids
Feces
Female reproductive system
external genitalia
fertilization
genital ducts
implantation
mammary gland
ovary
placenta
vagina
Fenestrae
Fenestrated capillaries
Fenestrated membrane
Fever blisters
Fiber(s)
alveolar crest
anchoring
ascending
cardiac muscle
collagen
thick skin
collagenous
dentoperiosteal
descending
of dorsal root ganglion
elastic
extracellular matrix
intrafusal

muscle
nerve
Meissner's
myelinated
olfactory area
pacinian corpuscle
unmyelinated
Purkinje
reticular
Sharpey's
skeletal muscle
smooth muscle
Fiber bundle, collagen
Fibrillin
Fibrills, collagen
Fibrinogen
Fibrinolysin
Fibroblast growth factor-4 (FGF-4)
Fibroblast growth factor-8 (FGF-8)
Fibroblasts
arterial
cornea
ganglion
kidney
pulp
sclera
testis
Fibrocartilage
Fibronectin
Fibrous astrocyte
Fibrous layer
of cartilage
iris
Fibrous periosteum
Fibrous sheath
Fibrous tissue
Fibrous trabecula
Fibrous tunic
Fibulin-1
Fibulin-5
Filaggrin
Filamentous bodies
Filaments
intermediate
myofilaments
neurofilament
thick
thin
Filiform papillae
Filopodia
Filtration barrier
Filtration slits

Fimbriae
Fimbrin
First meiotic division
Fission
Fixation
Flagella
Fluid
  cerebrospinal
  extracellular
Folds
Foliate papillae
Follicle(s)
Follicle-associated epithelium
Follicle-stimulating hormone (FSH)
Follicular cells
  ovary
  primary follicles
  secondary follicles
Follicular fluid
  graafian follicle
  secondary follicles
Follicular phase
Folliculostellate cells
Foramen cecum
Formed elements of blood
Fovea centralis
Fragmentins
Free gingiva
Free radicals
Free surfaces, of epithelium
FSH
Functional layer
Fundic glands
Fungiform
Fungiform papillae
Furcation

G

G actin
G cells
G_1 phase, of cell cycle
G_2 phase, of cell cycle
G protein complexes
G protein–linked receptors
GABA
Galactorrhea
Gallbladder
Gallstones (biliary calculi)
GALT. *See* Gut-associated lymphoid tissue (GALT)
Ganglion
  dorsal root

- fibroblasts
- sensory
- sympathetic

Ganglion cell(s)
- axon to optic nerve
- melanopsin-containing

Ganglion cell layers
Gaseous exchange
Gases, transport of
Gastric glands
Gastric pits
- esophagogastric junction
- fundic stomach
- pyloric gland

Gastrin
Gastrinoma
Gated ion channel
Gelatinase
General stromal layers
Genital ducts
- ductus deferens
- epididymis
- rete testis
- tubuli recti

Genital herpes infection
Germinal centers
Germinal epithelium
Germinativum, stratum
Gigantism
Gingiva
Gingival margin
Gingival sulcus
Glabrous skin
Gland(s)
- accessory
- acinar
- alveolar
- apocrine
- Bowman's
- bulbourethral
- ceruminous
- ciliary
- compound tubuloacinar
- compound tubuloacinar (alveolar)
  - mixed
  - mucous
  - serous
- eccrine
- eccrine sweat
- endocrine
- exocrine
  - multicellular

unicellular
holocrine
intraepithelial
lacrimal
of lingual tonsils
meibomian
merocrine
mixed
mucous
multicellular
parathyroid
parotid
pharyngeal tonsils
pineal
pituitary
pituitary-dependent endocrine
prostate
salivary
sebaceous
seromucous
serous
sublingual
submandibular
suprarenal
sweat
tarsal
thyroid
tubuloacinar
unicellular
von Ebner
Glands of Brunner, duodenum
Glands of Littré
Glands of von Ebner
circumvallate papilla
tongue
Glandular
Glans penis
Glassy membrane
hair
Glaucoma
Glioblastoma
Glisson's capsule
liver
Globular proteins
Globulins
Glomerular basal lamina
Glomerulus
kidney
Gluconeogenesis
Glycerophosphocholine
Glycine
Glycogen

liver
oviduct
Glycogen deposits
Glycoproteins
Glycosaminoglycans (GAGs)
Glycosylation
Goblet cells
appendix
colon
duodenum
ileum
intrapulmonary bronchi
jejunum
large intestine
of small intestine
trachea
tracheal epithelium
Golgi
Golgi apparatus
cis face
medial face
trans face
Golgi complex. *See* Golgi apparatus
cis-Golgi network
Golgi phase
Golgi tendon organs
Golgi type II cells
Golgi zone (GZ)
Gonadotropes type II
Gonadotrophs
Gonorrhea
Graafian follicle
Granular layers
cerebellum
cerebral
of gray matter
Purkinje cell
white matter
Granule(s)
azurophilic
matrix
secretory
specific
tertiary
zymogen
Granule cells
Granulocyte
colony-stimulating factor
development
macrophage colony-stimulating factor
Granulocytic series
Granulocytopoiesis

Granulomere
Granulosa cells
Granulosa lutein cells
Granulosum, stratum
Graves disease
Gray commissure
Gray matter
Greater visual acuity
Groove
Ground substance
Growth factors
  hemopoietic
  synthesize
Guillain-Barré syndrome
Gut-associated lymphoid tissue (GALT)

H

H zone
Hair
Hair cells
  inner
  neuroepithelial
  outer
  type I and type II
Hair follicles
  lip
  thick skin
Hair root
Hair shaft
Hammer. *See* Malleus
Haploid (N) spermatids
Hard palate
  collagen fiber bundles
  connective tissue
  rete ridges
Hassall's (thymic) corpuscles
Haversian canals
hCG. *See* Human chorionic gonadotropin
H_2CO_3
HCO_3
HDL
Heart
  valves of
Heavy meromyosin
Helical arteries
Helicine arteries
Helicotrema
Hematopoietic stem cell
Hematoxylin
Hemidesmosomes
Hemolytic jaundice

Hemopoiesis
  erythrocyte development
  granulocyte development
  hemopoietic stem cells
  yellow marrow
Hemopoietic growth factors
Hemorrhage of pulp
Henle's layer
Henle's loop
Hensen cells
Heparan sulfate
Heparin
Hepatic artery
Hepatic lobule
Hepatic sinusoids
Hepatitis
Hepatitis A
Hepatitis B
Hepatitis C
Hepatitis D
Hepatitis E
Hepatocytes
Hereditary hemochromatosis
Herpetic stomatitis
Herring bodies
Hexosamine
Hexuronic acids
High endothelial vessels
High ion gradient
Hilum
Histamine
Histological organization
Histophysiology
  blood and hemopoiesis
  cartilage and bone
  circulatory system
  connective tissue
  distal tubule
  ear
  endocrine system
  endometrium
  epithelium
  eye
  follicle maturation
  Henle’S loop functions
  juxtaglomerular apparatus
  lymphoid tissue
  male reproductive system
  myometrium
  nervous tissue
  proximal tubule
  proximal tubule function

ultrafiltrate formation
urine concentration
HLA. *See* Human leukocyte antigen
Hodgkin's disease
Holocrine gland
Horizontal cells
Hormone(s)
antidiuretic
autocrine
endocrine
mechanisms
amino acid derivatives
nonsteroid-based
steroid-based
paracrine
pituitary gland
releasing
thyroid
release
synthesis
uterine response to
Hormone-sensitive lipase
Horn
dorsal
ventral
Human central incisor roots
Human chorionic gonadotropin
Human leukocyte antigen (HLA)
Humoral immune response
Humorally mediated immune response
Huntington's chorea
Huxley's layer
Hyaline cartilage
fingernail
intrapulmonary bronchus
lung
trachea
Hyaline layer of hopewell-Smith
Hyaline membrane disease
Hyalomere
Hyaluronic acids
Hydatidiform mole
Hydrogen ion channels
Hydrolytic enzymes
Hydropic swelling
Hydroxyindole
Hydroxylation
Hydroxylysine
Hydroxyproline
Hyperopia
Hyperopic vision
Hyperparathyroidism

Hyperthyroidism
Hypodermis
Hyponychium
Hypophyseal portal veins
Hypophyseal stalk
Hypophysis. *See* Pituitary gland
Hypothalamo-hypophyseal tract
Hypothalamus

I

I bands
IDL
IgE receptors
Ileum
Iliac nodes
Immune response
  cell-mediated
  humoral
Immunoglobulin
  IgE
  surface
Impulse, generation
Incisor
Incisure, Schmidt-Lanterman
Inclusions
Incus
Inducible T reg cells
Infection, lymph nodes during
Infectious mononucleosis
Inferior hypophyseal arteries
Inferior longitudinal
Inflammatory bowel disease
Inflammatory response
Infraglottic cavity
Infundibular recess
Infundibular stalk
Infundibular stem
Infundibulum
Inguinal nodes
Inhibin
Inhibitory synapse
Innate immune system
Inner capsule, of muscle spindle
Inner cell mass
Inner cellular layer
Inner circular muscle
Inner circular muscle layer
  duodenum
  esophagus
  oviduct
Inner circumferential lamellae
Inner ear

Inner enamel epithelium
Inner glassy membrane
Inner hair cells
Inner limiting membrane
  fovea centralis
Inner longitudinal
Inner longitudinal layer
  ureter
  urinary bladder
  uterus
Inner nonpigmented epithelium
Inner nuclear layer
Inner nuclear membrane
Inner phalangeal cells
Inner pillar cells
Inner plexiform layer
Inner spiral cells
Inner sulcus cells
Inner tunnel
Inner tunnel of Corti
Innermost oblique
Inositol family
Insulin resistant
Insulin-dependent diabetes
Insulin-like factor
Integral proteins
Integrin(s)
Integrin molecules
Integument
Interalveolar septum
Intercalated cells
Intercalated discs
Intercalated ducts
Intercellular bridges
Intercellular canaliculi
Interdental septum
  human central incisor roots
Interferon-γ
Interleukin
  IL-1
  IL-3
  IL-7
Interleukin-6
Interlobar arteries
Interlobular artery
Interlobular vessels
Intermediate cells
Intermediate filaments
Intermediate microfilaments
Intermembrane space
Internal elastic lamina
Internal granular layer

Internal mesaxon
Internal pyramidal layer
Internal respiration
Internal root sheath, hair
Internal spiral sulcus
Internal spiral tunnel
Interneurons
Internodes
Interoceptors
Interpapillary pegs
Interphase
Interplaque regions
Interpreting microscopic sections
Interstitial cells
Interstitial cells of Leydig
Interstitial growth
Interstitial lamella
Intervillous space
Intracellular digestion
Intracellular messenger systems
Intracytoplasmic receptors
Intraepithelial glands
  hard palate
Intrafusal fibers
Intraglandular cleft
Intraglomerular mesangial cells
Intralobular ducts
Intranuclear receptors
Intrapulmonary bronchus
Intrapulmonary conducting
Intrapulmonary region
Intrinsic muscle
Intrinsic pathway
Inverted cell(s)
Involucrin
Involution
Iodopsin
Iodopsin-forming cones
Iodotyrosine dehalogenase
Ion channels
  gated
Ions
Iris
Iron hematoxylin
Ischemic injury
Islands, cerebellar
Islet of Langerhans
Isogenous group
Isthmus of uterine tube
Itching
Ito cells

J

Jaundice (icterus)
Jejunum
Junction(s)
  adherens
  epithelium
  gap
  myoneural
  septate
Junctional adhesion molecules
Junctional complexes
Junctional epithelium
Junctional feet
Junctional folds
Juxtaglomerular apparatus
Juxtaglomerular cells
Juxtamedullary nephrons

K

Kaposi sarcoma of liver
Keloid formation
Keratin 1
Keratin 5
Keratin 10
Keratin 14
Keratin filaments
Keratin formation
Keratinized epithelium
Keratohyalin
Keratohyalin granules
Keratohyalin-enveloped tonofilament
Kidney
  Bowman's capsule
  capsule
  collecting tubules
  cortex
  distal tubule
  glomerulus
  medulla
  nephron
  pelvis
  proximal tubule
  thin limbs of Henle's loop
  uriniferous tubule
Kidney stones
Killer activating receptors
Killer cells, natural
Killer inhibitor receptors
Kinesin
Kinocilia
Krause's end bulbs

Kupffer cells

L

Lacrimal glands
  eye
  tunics of eye
Lactating mammary gland
Lacteal
Lacteal capillary
Lacunae
  Howship's
Lamellae
  of bone
  circumferential
    external
    inner
    outer
  interstitial
Lamellar bodies
Lamellar systems
Lamina. *See also* Layer(s)
  elastic
    external
    internal
  external
Lamina densa
Lamina lucida
Lamina of cones
Lamina of rods
Lamina propria
  anorectal junction
  appendix
  bronchiole
  cardiac stomach
  colon
  core of villus
  esophagogastric junction
  esophagus
  fundic stomach
  gallbladder
  ovary
  oviduct
  pyloric gland
  small intestine
  stomach
  taste bud
  trachea
  urinary bladder
  vagina
Lamina rara
Lamina reticularis
Laminin

receptors
Langerhans cells
Langerin
Large intestine
cells of
micriobiota
Large veins
Laryngeal cartilages
Larynx
Lateral surfaces, of epithelium
Layer(s). *See also* Lamina
chondrogenic
choriocapillary
endothelial layer
external
pyramidal
fibrous
ganglion cell
ganglion cells
general stromal
granular
external
internal
inner longitudinal
inner nuclear
inner plexiform
middle circular
molecular
multiform
optic nerve fiber
outer longitudinal
outer nuclear
outer plexiform
Purkinje cell
pyramidal, internal
retina
rods and cones
suprachoroid
vascular
LDL
Lens
Lens fiber
Leprosy
Leptin
Leukocytes
uterus
vagina
Leukotrienes
LH. *See* Luteinizing hormone
Ligands
Light bands
Light cells

taste bud
Light meromyosin
Light meromyosin moiety
Light microscopy
terminology of staining
Limbus
Limbus spiralis
Linear acceleration
Lingual
Lingual papillae
Lingual tonsils
Lining epithelium
Lining mucosa
Lipase
hormone-sensitive
lipoprotein
Lipid droplets
Lipid envelope
Lipids
storage of
synthesis of
Lipofuscin
Lipoprotein(s)
Lipoprotein lipase
Lipotropic hormone (LPH)
Lips
Liver
endocrine functions
exocrine function
Ito cells
Kupffer cells
Liver acinus
Lobules
liver
mammary gland
parotid gland
of pineal body
of thymus
Lobuli testis
Longitudinal section, of peripheral nerve
Loose connective tissues
Loricrin
Lucidum, stratum
Lumen
appendix
of arteriole and venule
of artery
of bladder
blood–air barrier
bronchiole
cardiac stomach
colon

of compound tubuloacinar (alveolar) serous gland
ductus deferens
duodenum
of elastic artery
esophagus
of esophagus
fundic stomach
gallbladder
ileum
intestinal
of lymphatic vessel
mammary gland
oviduct
prostate gland
seminal vesicle
sublingual gland
of sublingual gland
of sweat gland
trachea
ureter
urinary bladder
uterus
of ventricle
of venule
Lung tissue
bronchiole
intrapulmonary bronchus
Lunula
Lupus. *See* Systemic lupus erythematosus
Luteal phase
Luteinizing hormone (LH)
Lymph nodes
Lymph vascular system
Lymph vessels
esophagus
hard palate
intraepithelial glands
liver
olfactory area
Lymphatic capillary(ies)
Lymphatic drainage
Lymphatic infiltration
Lymphatic nodules
appendix
lung
Lymphatic vascular system
Lymphatic vessels
afferent
efferent
Lymphoblasts
Lymphocytes
B cells

small
T cells
Lymphoid cells
anorectal junction
appendix
of reticular connective tissue
Lymphoid nodules
Lymphoid stem cell
diffuse
encapsulated
Lymphoid tissue
bronchus-associated
cells of
diffuse
encapsulated
gut-associated
lymph nodes
mucosa-associated
spleen
thymus
tonsils
Lysine
Lysosomal enzymes
Lysosomal storage diseases
Lysosomes
Lysozyme

M

M cells
M discs
M phase, of cell cycle
Macrophage colony-stimulating factor
Macrophages
Macula
Macula adherens
Macula densa
juxtaglomerular apparatus
kidney
Maculae adherents
Major histocompatibility complex (MHC)
MHC I molecules
MHC II molecules
MHC II restriction
Male gamete
Male reproductive system
accessory glands
genital ducts
histophysiology
penis
testes
urethra
Malignant melanoma

Malleus
Mallory-Weiss syndrome
Malpighi, stratum
Mammary glands
Mannitol
Mannose groups
MAPs. *See* Microtubule-associated proteins
Marfan's syndrome
Marginal zone
Marrow, bone
Martinotti cells
Masson's trichrome
Mast cells (MCs)
Masticatory mucosa
Matrix
  cartilage
    elastic
    embryonic
    fibrocartilage
    hyaline cartilage
    interterritorial (intercapsular)
    territorial (capsular)
  extracellular
  granules
Matrix space
Mechanoreceptors
Median eminence
Median sulcus
Mediastinum testis
Medium veins
Medulla
  hair
  kidney
  of lymph nodes
  ovary
  suprarenal glands
  of thymus
Medullary cords
Medullary rays
Medullary sinus
Medullary sinusoids
Megakaryocytes
Meibomian glands
Meiosis
Meiosis phase
Meissner's corpuscles
Melanin
  synthesizing
Melanin formation
Melanocytes
  sclera
  thick skin

Melanocyte-stimulating hormone (MSH)
Melanopsin-containing ganglion cells
Melanosomes
Melanotropic hormone (MSH)
Melatonin
Membrana granulosa
Membrane(s)
  basilar
  Bowman's
  Descemet's
  elastic
  epithelial
  external limiting
  fenestrated
  inner limiting
  mucous
  nuclear
    inner
    outer
  otolithic
  postsynaptic
  presynaptic
  tectorial
  tympanic
  vestibular
Membrane proteins
Membrane resting potential
Membrane trafficking
Membrane transport proteins
Membrane-coating granules
Membranous labyrinth
Membranous urethra
Memory cell
  B
  T
Ménière's disease
Meninges
Menstrual phase
Merkel cells
Merkel's disks
Merocrine gland
Meromyosin
  heavy
  light
Mesangial cells
Mesaxon
  external
  internal
Mesenchymal cells
Mesenchymal connective tissue
Mesenchymal tissues
Mesoderm

Mesothelial cells
Mesothelium
Mesovarium
Messenger ribonucleic acid (mRNA)
Metamyelocytes
  basophilic
  eosinophilic
  neutrophilic
Metaphase
Metaplasia
Metarterioles
Metastatic melanoma
Microbiome
Microfibrillar
Microfibrils
Microfilaments
Microfold cells
Microglia
Microphthalmia-associated transcription factor
Microtubule(s)
  A
  B
Microtubule-associated proteins (MAPs)
Microtubule-organizing center (MTOC)
Microvilli
Midcortical
Midcortical nephrons
Middle circular muscle layer
  ureter
  urinary bladder
  uterus
Middle ear
Mid-maturation phase
Milk
  mammary gland
Minor calyx
  renal papilla
Minor mixed salivary glands
Minor mucous salivary glands
Mitochondria
  of cardiac muscle
  of epithelium
  of fibroblasts
  liver
  of myoneural junction
  of neuron
  of primary afferent terminal
  of Schwann cell
  of skeletal muscle
Mitosis
Mitral cells
Mixed gland

Modified ependymal cells
Modiolus
Molar tooth
Molecular layer
  of cerebellum
  of cerebrum
  of gray matter
Molecules
  CD4
  cell adhesion
  circular DNA
  HLA
  integrin
  junctional adhesion
  MHC 1
  MHC II
  myosin
  signaling
  tropocollagen
  ubiquitin
Monocytes
Monoiodinate tyrosine (MIT)
Morula
Motor cell bodies
Motor end plates
Motor neurons
mRNA. *See* Messenger ribonucleic acid
MSH. *See* Melanocyte-stimulating hormone
MSX-1
MSX-2
MTOC. *See* Microtubule-organizing center
Mucicarmine stain
Mucin
Mucinogen
Mucoperiosteum
Mucosa
  colon
  esophagus
  intrapulmonary bronchi
  jejunum
  oviduct
  small intestine
  trachea
  vagina
Mucosa associated lymphoid tissue (MALT)
Mucosal mast cells
Mucous
Mucous acinus
Mucous cells
  pyloric gland
  sublingual gland
Mucous connective tissues

Mucous glands
Mucous membrane
  lips
Mucous neck cells
  fundic gland
Mucous secretory products
Mucus
  secretion
Mucus-secreting cells
Müller cells
Müllerian-inhibiting factor
Multicellular glands
Multiform layer
Multilocular adipose tissue
Multiple myeloma
Multipolar cell
Multipolar cell bodies
Multipolar neuron
Multipolar neurons, cell bodies of
Multiunit type
Muscle(s)
  cardiac
    longitudinal section
    transverse section
  contraction
  cramps
  intrapulmonary bronchi
  mesodermally derived
  relaxation
  skeletal
  smooth
  striated
  unitary
Muscle fibers
Muscle spindles
Muscular arteries
Muscular dystrophy, Duchenne's
Muscularis
  oviduct
  ureter
  vagina
Muscularis externa
  colon
  duodenum
  esophagogastric junction
  esophagus
  fundic stomach
  gallbladder
  small intestine
  stomach
Muscularis mucosae
  appendix

cardiac stomach
colon
duodenum
esophagogastric junction
esophagus
fundic stomach
jejunum
pyloric gland
small intestine
stomach
Myasthenia gravis
Myelin
Myelin sheath
Myelinated axons
Myelinated nerve fiber
Myeloblast
Myelocytes
basophilic
eosinophilic
neutrophilic
Myeloma, multiple
Myocardium
Myoepithelial cells
sublingual gland
sweat gland
thick skin
Myoepithelial contraction
Myofibrils
Myofibroblasts
Myofilaments
Myoid cells
Myomesin
Myometrium
Myoneural junctions
Myopia
Myopic vision
Myosin
Myosin heavy chain
Myosin light chains
Myosin light-chain kinase
Myosin molecules

N

Na^+ K^+ pump
NADPH oxidase deficiency
Nail(s)
Nail bed
Nail body
Nail groove
Nail plate
Nail root

Nail wall
Naïve T cells
Nasal cavity
Natural killer (NK) cells
Natural T killer cells
Natural T reg cells
Nebulins
Neck of tooth
Necrotic fragments
Necrotizing ulcerative gingivitis
Negative charge
Negative end, of thin filaments
Negative feedback
Neocortex
Nephron
Nerve(s)
  circumvallate papilla
  cochlear
  spinal
  suprarenal glands
  trachea
Nerve bundles
Nerve cell bodies
Nerve deafness
Nerve fibers
  of dermis
  Meissner's
  myelinated
  olfactory area
  pacinian corpuscle
  pulp
  unmyelinated
Nerve terminal
Nervous system
  autonomic
  central
  enteric
  parasympathetic
  peripheral
  somatic
  sympathetic
Nervous tissue
  blood-brain barrier
  neurons
  peripheral nerves
  supporting cells
Net filtration force
Network
  cis-Golgi
  trans-Golgi
Neural crest
Neurilemma

Neuroectoderm
Neuroepithelial cells
  tongue
Neuroepithelial hair cells
Neurofilaments
Neuroglia
Neuroglial cells
Neuroglial supporting cells
Neuroglial tumors
Neurohypophysis
Neurokeratin
Neurolemma
Neuron cell body
Neurons
  action potential
  conductivity and types
  membrane resting potential
  motor
  multipolar
  myoneural junctions
  neurotransmitter substances
  pseudounipolar
  sensory
  unipolar
Neuropil
Neurotransmitter substances
Neurotubules
Neurovascular bundles
Neurovascular cells
Neutrophilic chemotactic factors
Neutrophilic metamyelocyte
Neutrophilic myelocyte
Neutrophilic stab (band) cell
Neutrophils
Newly synthesized mediators
Nexus
Nexus (gap junctions)
Nipple
Nissl bodies
Nitric oxide (NO)
NK cells. *See* Natural killer (NK) cells
NO. *See* Nitric oxide
Nociceptors
Node(s)
  aortic
  atrioventricular
  axillary
  cervical
  iliac
  inguinal
  lymph
  sinoatrial

tracheobronchial
Node of Ranvier
Nodule(s)
lymphatic
lymphoid
Nodulocystic type
Noncytosolic proteins
Non–insulin-dependent
Nonkeratinized epithelium
Nonmotile
Nonmyelinated axon
Nonmyelinated fibers
Nonspecific cytotoxicity
Nonspecificity
Nonsteroid-based hormones
Norepinephrine medulla
Normoblasts
Nuclear bag
Nuclear chain
Nuclear envelope
Nuclear membrane
Nuclear pore complex
Nuclear pores
Nuclear thyroid hormone-receptor protein
Nuclei
Nucleoli
Nucleolus
of chromaffin cells
of endothelial cells
of neuron
of perikaryon
Nucleolus-associated chrornatin
Nucleus
of cardiac muscle cells
in central nervous system
of chondrocytes
of chromaffin cells
of chromophobes
of connective tissue cells
cornea
corpus luteum
of endothelial cells
of epithelial cells
of erythrocytes
esophagus
of fat cells
of fibroblasts
of goblet cells
of Kupffer cell
of lymphocytes
of mesenchymal cells
of neuroglia

of neurons
oviduct
of perikaryon
of pituicytes
of Purkinje cell
round
of skeletal muscle cells
of smooth muscle cells
Null cells

O

Obesity
Obstructive jaundice
Occluding junctions
liver
Occludins
Odland bodies
Odontoblastic layer
Odontoblasts
Odontogenesis
Odontomas
Odorant
Odorant receptors
Odorant-binding proteins
Olfaction mechanism
Olfactory cells
Olfactory epithelium
Olfactory mucosa
Olfactory region
Oligodendroglia
Oligodendroglioma
Oligosaccharidases
Oncotic pressure
Oocyte
Oocyte nucleus
Open circulation
Opsin
Optic disc
Optic nerve
Optic nerve fiber layer
Ora serrata
Oral cavity
Oral cavity proper
Oral epithelium
Oral mucosa
Oral region
Orbicularis oculi
Orbicularis oculi muscle (OOM)
Organ of Corti
Organelles
Orthochromatophilic erythroblasts
Orthodromic spread

Osmolarity
Osmotic concentration gradient
Osseous spiral lamina
Ossicles
Ossification
  endochondral
  intramembranous
Ossification centers
  epiphyseal
  primary
  secondary
Osteoblasts
Osteocytes
Osteogenic cells
Osteogenic periosteum
Osteomalacia
Osteons
  human central incisor roots
Osteopetrosis
Osteoporosis
Otoconia
Otolithic membrane
Otoliths
Outer capsule
Outer circumferential lamellae
Outer dense fibers
Outer enamel epithelium
Outer fibrous layer
Outer hair cells
Outer layer
Outer longitudinal layer
  duodenum
  esophagus
  fundic stomach
  oviduct
  ureter
  urinary bladder
  uterus
Outer longitudinal smooth muscle layer
Outer nuclear layer
  fovea centralis
Outer nuclear membrane
Outer phalangeal cells
Outer pigmented epithelium
Outer pillar cells
Outer plexiform layer
  fovea centralis
Outer spiral sulcus
Outer tunnel
Oval windows
Ovarian cycle
Ovarian follicles

Ovarian ligament
Ovary
Oviduct
Ovulation
Oxidative enzymes
Oxyntic cells
Oxyphils
Oxytocin

P

P site
Pacinian corpuscles
Paget's disease
  of bone
Paget's disease of nipple
Palate
Palatine
Palatine tonsils
Pale type A
Pale type A spermatogonia
Palpebral conjunctiva
  eyelid
PALS. *See* Periarterial lymphatic sheaths
Panacinar emphysema
Pancreas
Pancreatic acinar cell
Pancreatic acinus
Pancreatic duct
Pancreatic lipase
Paneth cells
  duodenum
  ileum
  jejunum
Papanicolaou (pap) smear
Papilla
  dermal (*See* Epidermal ridges)
  thick skin
Papillary ducts
Papillary layer
Paracortex
  of lymph node
Paracrine hormones
Paraffin
Parafollicular cells
Parasympathetic impulses
Parasympathetic nervous system
Parathyroid glands
Parathyroid hormone (PTH)
Paraventricular nuclei
Parenchyma
Parenchymal cells
  parathyroid gland

pineal body
thyroid gland
Parietal cells
cardiac stomach
fundic gland
fundic stomach
Parietal layer
Parietal pleura
Parkinson's disease
Parotid gland
Pars anterior
Pars ciliaris
Pars distalis
Pars intermedia
Pars iridica
Pars iridica retinae
Pars nervosa
Pars optica
Pars recta
Pars tuberalis
Particles
elementary
signal recognition
Passive diffusion
Pathways
extrinsic
intrinsic
PC. *See* Palpebral conjunctiva
Peg cells
Pelvic inflammatory disease (PID)
Pelvis
Pemphigus vulgaris
Pendrin
Penicillar arteries
Penicilli
Penile
Penis
Peptic ulcers
Peptide bond
Peptidyl transferase
Perforins
Periarterial lymphatic sheaths (PALS)
Perichondria
Perichondrium
Pericytes
Perikaryons
Perimysium
Perineurium
Perinuclear cistern
Periodental ligament
Periodic acid–Schiff reaction (PAS)
Periodicity, 67-nm

Periodontal ligament
  gingiva
  human central incisor roots
Periosteal bud
Periosteum
  fibrous
  osteogenic
Peripheral nerves
Peripheral nervous system (PNS)
Peripheral proteins
Peripheral T-cell lymphoma, spleen
Peritendineum
Peritrichial nerve endings
Perlacans
Permanent dentition
Peroxisomes
Peyer's patches
Phagocytose
Phagocytose antigens
Phagocytosing
Phagocytosis
Phagolysosomes
Phalangeal cells
  inner
  outer
Phalangeal processes
Pharyngeal
Pharyngeal region
Pharyngeal tonsil
Pharynx
Pheomelanin
Phimosis
Phosphatidylglycerol
Phosphorylates
Phosphorylation
Photoreception
PHSC. *See* Pluripotential hemopoietic stem cell
Pia mater
PID. *See* Pelvic inflammatory disease
Pigment cells 5
  ciliary body
  iris
Pigment epithelium
  pars optica
  retina
Pigment epithelium layer
Pigment layer
Pigmented epithelium
  fovea centralis
  iris
Pillar cells
  inner

outer
Pineal body
Pinealocytes cells
Pinna. *See* Auricle
Pinocytosis
Pinocytotic vesicles
Pituicytes
Pituitary gland
infundibular stalk
pars anterior
pars intermedia
pars nervosa
tuberalis
Pituitary somatotrope adenoma
Pituitary-dependent endocrine glands
Placenta
Placental septum
Placental structure
Plakoglobins
Plakophilins
Plaque
Plaque regions
Plasma
Plasma cells (PC)
intraepithelial glands
jejunum
of lymph node
of lymphatic infiltration
of lymphatic system
of lymphatic vessel
of mast cells
of spleen
of thymus
Plasmalemma
Plastic polymer
Plastic section
Plate(s)
elastic cartilage
epiphyseal
hyaline cartilage
Platelets
Plates of liver cells
Plectin
Plexiform layer
Plicae circulares
Pluripotent hemopoietic stem cells (PHSC)
Pluripotent(ial) cells
Pluripotential hemopoietic stem cell (PHSC)
Plus end, of thin filament
Pneumonia
PNS. *See* Peripheral nervous system
Podocyte(s)

Podocyte cell body
Polychromatophilic erythroblasts
Polycythemia vera
Polydipsia
Polypeptides
Polyphagia
Polysome
Polyuria
Pompe's disease
Popliteal lymph node
Portal acinus
Portal areas
Portal lobules
Portal triad
Portal vein
Positive charge
Postcapillary venules
Posterior chamber
  ciliary body
  iris
Posterior compartment
Posterior mucous glands
Postganglionic cell bodies
Postganglionic sympathetic ganglion cells
Posthitis
Postpartum pituitary infarct
Postsynaptic membrane
Potassium leak channel
PP cells
Precapillary sphincters
Precursor cells
Pre-Descemet layer
Preformed mediator
Premolar
Preprocollagens
Prepuce
Presynaptic membrane
Presynaptic membrane docking proteins
Prickle cells
Primary afferent terminal
Primary capillary plexus
Primary crypts
Primary enamel knot
Primary follicles
Primary mediator
Primary oocyte
  graafian follicle
  ovary
  primary follicles
Primary polycythemia
Primary spermatocytes
Primordal follicles

Primordial follicles
Principal cells
Principal piece
Principal stain
Procollagen
Procollagen peptidase
Proerythroblasts
Progenitor cells
Prolactin
Proline
Promyelocytes
Proopiomelanocortin
Propeptides
Prophase
Pro-prioceptors
Prostacyclins
Prostaglandin E_2
Prostate gland
Prostate glands
Prostate-specific antigen (PSA)
Prostatic concretion
Prostatic concretions
Prostatic portion
Prostatic urethra
Proteasomes
Protein(s)
  C
  carrier
  docking
  globular
  integral
  membrane transport
  microtubule-associated
  modification of
  noncytosolic
  peripheral
  presynaptic membrane docking
  secretory
  signal
  synthesis of
  unregulated
  vesicular docking
  voltage-sensitive
  ZO-2
  ZO-3
  ZO-l
Proteoglycans
Proton pumps
Proximal convoluted tubules
Proximal tubules
Pruritus
PSA. *See* Prostate-specific antigen

Pseudostratified ciliated columnar epithelium
Pseudostratified columnar epithelium
Pseudostratified epithelium
Pseudostratified stereociliated epithelium
Pseudostratified type of epithelium
Pseudostratified-to-stratified column epithelium
Pseudounipolar neuron
Psoriasis vulgaris
PTH. *See* Parathyroid hormone
Pubis
Pulmonary artery
Pulmonary circuit
Pulmonary neuroepithelial bodies
Pulmonary vein
Pulp
  splenic
    red
    white
  teeth
Pulp arterioles
Pulp chamber
Pulp cords
Pump(s)
  calcium
  Na^+ K^+
Pupil
  iris
Purkinje cells
Purkinje fibers
Pyloric glands
Pyramidal cells
Pyramidal layer
  external
  internal

R

Radial growth phase
Radial spoke
Radicular dentin
Ranvier, node of
Raynaud's disease
RBC (red blood cells). *See* Erythrocyte
Receptor(s)
  acetylcholine
  dihydropyridine-sensitive
  killer activating
  killer inhibitor
  laminin
  ryanodine
  signal recognition particle
  T cell

transferrin
Receptor-mediated endocytosis
Receptor-mediated transport
Receptor molecules
Recess, infundibular
Rectum
Red blood cells (RBCs). *See also* Erythrocyte
blood–air barrier
interalveolar septum
kidney
Red bone marrow
Red pulp, spleen
Refractory period
Regenerative cells
Regulated secretion
Regulated secretory proteins
Regulatory molecules/ions
Relaxation
Releasing cells
Releasing hormones
Renal artery
Renal capsule
Renal columns
Renal corpuscles
Renal interstitium
Renal medulla
Renal papilla
Renal pyramids
Renin
RER. *See* Rough endoplasmic reticulum
Residual bodies
Resistin
Resorption of endolymph
Respiration mechanism
Respiratory bronchioles
bronchiole
lung
terminal bronchioles
Respiratory epithelium
Respiratory portion
Respiratory region
Respiratory system
conducting portion
extrapulmonary region
gaseous exchange
intrapulmonary region
respiratory portion
Resting gland
Resting length
Resting potential
Rete apparatus
Rete ridges

hard palate
lip
Rete testis
Reticular cells
adventitial
dendritic
epithelial
Reticular connective tissue
Reticular fibers
Reticular layer
Reticulocytes
Retina
detached
impulse generation and transmission in
tunica
tunics of eye
Retinal pigment epithelium
Retinal tunic
Retinoblastoma
Retinol-binding protein 4
Retrograde
Rhodopsin
Rhodopsin-synthesizing rods
Ribonucleic acid (RNA)
messenger
ribosomal
synthesis of
transfer
Ribophorins
Ribosomal ribonucleic acid
Ribosomes
Ribs
Ridges
dermal
epithelial
RNA synthesis
Rods
lamina of
Rokitansky-Aschoff sinuses
Root(s)
dorsal
ventral
Root anchors
Root canal
Root formation
Root hair plexus
Rotational acceleration
Rough endoplasmic reticulum (RER)
of adipocytes
liver
of mast cells
of Schwarm cell cytoplasm

tracheal epithelium
Round nuclei
Round windows
rRNA. *See* Ribosomal ribonucleic acid
Ruffini's corpuscles
Ruffini's endings
Ryanodine receptors

S

S1
S_1 fragment
S_2 fragment
S phase, of cell cycle
SA node. *See* Sinoatrial node
Saccules
Safranin-O
Saliva
Salivary glands
Sarcolemma
Sarcomere
Sarcoplasm
Sarcoplasmic reticulum (SR)
Sarcosomes
Satellite cells
Scala tympani
Scala vestibuli
Scanning electron microscopy
Schmidt-Lanterman incisures
Schwann cell(s)
Schwann cell cytoplasm
Sclera
tunics of eye
Scrotum
Scurvy
Seasonal affective disorder (SAD)
Sebaceous glands
lip
mammary gland
thick skin
Sebum
Second meiotic division
Second messengers
Secondary capillary plexus
Secondary crypts
Secondary enamel knot
Secondary (Vesicular) follicle
Secondary mediator
Secondary messenger system
Secondary ossification centers
Secondary spermatocytes
Secretin

Secretions
  constitutive
  regulated
Secretory antibodies
Secretory granules
  sweat gland
Secretory immunoglobulin A (sIgA)
Secretory portions
  eccrine sweat gland
  of sweat gland
Secretory products
  uterus
Secretory protein
Sectioning
Segmented columns
Semen
Semicircular canals
Semicircular ducts
Seminal fluid
Seminal vesicle
Seminal vesicles
Seminiferous epithelium
  cycles of
  testis
Seminiferous tubules
  testis
Sense of hearing
Sensory endings
Sensory fibers
Sensory ganglia
Sensory neurons
Sensory terminals
Septa
  of connective tissue
  interalveolar
  liver
  mammary gland
  of parathyroid gland
  parotid gland
  of pineal body
  of spleen
  testis
  of thymus
  of thyroid gland
  of tonsils
Septate junctions
SER. *See* Smooth endoplasmic reticulum
Serine protease
Seromucous glands
  trachea
Serosa
  colon

duodenum
esophagogastric junction
gallbladder
ileum
oviduct
small intestine
stomach
uterus
Serotonin
Serous
Serous acini
parotid gland
Serous cells
sublingual gland
Serous demilunes
sublingual gland
Serous glands
Serous units
Sertoli cells
functions
Serum
Sharpey's fibers
periodontal ligament
Sheath(s)
myelin
periarterial lymphatic
Sheath cuticle
Sheathed arterioles
Sickle cell anemia
Signal codon
Signal hypothesis
Signal peptidase
Signal protein
Signal recognition particle (SRP)
Signal recognition particle receptor
Signaling molecules
Silver stain
Simple columnar
Simple columnar epithelium
anorectal junction
esophagogastric junction
gallbladder
ovary
Simple cuboidal epithelium
Simple cuboidal epithelium–lined tympanic cavity
Simple diffusion
Simple epithelium
Simple squamous epithelial layer
Simple squamous epithelium
Sinoatrial node (SA node)
Sinuses
cortical

medullary
subcapsular
Sinusoid(s)
liver
medullary
Sinusoid, splenic
Sinusoidal capillaries
Sinusoidal lining cells
Skeletal muscle(s)
cells of
contraction of
longitudinal section
molecular structure of
tongue
transverse section
Skeletal muscle fibers
Skeleton, cardiac
Skin
cells of
derivatives of
dermis
epidermis
malignancies
Skin aspect
Sliding filament model, of skeletal muscle contraction
Small arterioles
Small intestine
Brunner's glands
cells of
crypts of Lieberkühn
villi
Small lymphocytes
Small proline-rich protein
Small veins
Smooth endoplasmic reticulum (SER)
Smooth muscle(s)
of arteries
of arterioles
bronchiole
bronchioles
ciliary body
and epithelium
esophagus
gallbladder
of heart valve
intrapulmonary bronchus
longitudinal section
lung
lymphatic
of lymphatic vessels
mammary gland
prostate gland

and sebaceous gland
of spleen
transverse section
ureter
urinary bladder
of veins
Smooth muscle cells
core of villus
interalveolar septum
Smooth muscle coat
Smooth muscle fibers
Sodium channels
Sodium ion channels
Somatostatin
Somatotropin
Space
intermembrane
matrix
peraxlal
sensory
subarachnoid
Space of Disse
Spaces of Nuel
Special senses
Specialized mucosa
Specialized zone of connective tissue
Spermatid
Spermatids
Spermatocytes
primary
secondary
Spermatocytogenesis
Spermatogenesis
Spermatogenic cells
Spermatogonia
type B
Spermatozoa
ductus deferens
Spermatozoon
Spermiogenesis
Sphincter(s)
precapillary
iris
Sphincter muscles
Sphincter pupillae
Spinal cord
cells of
Spinal nerves
Spindle apparatus
Spindle cell carcinoma
Spinosum, stratum
epidermis

Spiral cells
Spiral ganglion
Spiral ligament
Spiral organ of Corti
Spiral prominence
Spleen
Splenic artery
Splenic sinusoid
Splenic vein
Spongiocytes
Spongiosum, stratum
Spongy
Spongy urethra
Squames
  thick skin
Squamous cell carcinoma
Squamous epithelium
SR
SRP. *See* Signal recognition particle
Stab cell
  eosinophilic
  neutrophilic
Staining
Stalk, infundibular
Stapes
Start codon
Static equilibrium
Stellate cells
Stellate reticulum
Stem cells
  duodenum
  hematopoietic
  jejunum
  lymphoid
  multipotent hemopoietic
  myeloid
  pluriopotent hemopoietic
Stenosis
Stereocilia
  ductus deferens
Sterile
Steroid-based hormones
Stirrup. *See* Stapes
Stomach
Store lipids
Stratified epithelium
  squamous
Stratified squamous epithelium
  esophagogastric junction
Stratified squamous keratinized epithelium
Stratified squamous nonkeratinized epithelium
Stratified squamous partially keratinized epithelium

Stratum compactum
Stratum germinativum
Stratum spongiosum
Stratum vasculare
Stria vascularis
Striated border
Striated muscle
Stroke
Stroma
  cornea
  corpus albicans
  ovary
  primary follicles
  prostate gland
  sclera
  uterus
Subarachoid space
Subcapsular sinus
Subclavian artery
Subcortical white matter
Subendothelial connective tissue
Subepithelial connective tissue
Sublingual gland
Sublobular veins
Submandibular gland
Submucosa
  appendix
  colon
  duodenum
  esophagus
  fundic stomach
  ileum
  jejunum
  small intestine
  stomach
  trachea
  urinary bladder
  vagina
Subperiosteal bone collar
Succedaneous lamina
Succedaneous teeth
Sudan red
Sugar-glucose transporter-1
Sulcular epithelium
Sulcus cells
Sulcus terminalis
Superior hypophyseal arteries
Superior longitudinal
Supporting cells
Suprachoroid lamina
  sclera
Suprachoroid layer

Supraoptic nuclei
Suprarenal glands
Surface absorptive cells
  core of villus
  duodenum
  epithelium
Surface epithelial cells
Surface immunoglobulins
Surface lining cells
  esophagogastric junction
  fundic stomach
  pyloric gland
Surface-activated decapacitation factor
Surfactant
Surfactant apoproteins
Surfactant-like substance
Suspensory ligaments
Sustentacular cells
  olfactory epithelium
  tongue
Sweat glands
  apocrine
  appendages
  eccrine
  fingernail
  myoepithelial cell
  secretory granules
  thick skin
Sympathetic ganglia
Sympathetic nervous system
Synapse
  excitatory
  inhibitory
Synaptic cleft
Synaptic contacts
Synaptic vesicles
Syncytial knots
Syncytial trophoblasts
Synthesize growth factors
Synthesizing melanin
Systemic circuit
Systemic lupus erythematosus

T

T_3. *See* Triiodothyronine
T_4. *See* Thyroxine
T cell(s). *See also* T lymphocytes
  effector
  naïve
T cell receptors (TCRs)
T helper cells

T lymphocytes
  cytotoxic
  large
  small
T memory cells
T Reg cells
T tubules (transverse tubules)
Target cells
Tarsal glands
  duct of
  eyelid
Tarsal plate
Tastants
Taste buds
  basal cells
  blood vessels
  circumvallate papilla
  connective tissue
  dark cells
  lamina propria
  light cells
  Mucous glands
  skeletal muscle fibers
Taste hairs
Taste pores
Taste receptors
Tay-Sachs disease
TCA cycle
TCRs. *See* T cell receptors
Tears
Tectorial membrane
Teeth
Telopeptides
TER. *See* Transitional endoplasmic reticulum
Terminal(s)
  nerve
  primary afferent
Terminal arterial capillaries
Terminal arterioles
Terminal bars
Terminal bronchioles
Terminal cisternae
Terminal glycosylation
Terminal villi
Terminal web
Tertiary granules
Testes
  capsule
  seminiferous tubules
  stroma
Testicular cancer
Testicular transferrin

Testis
Testosterone
T_H0 cells
T_H1 cells
T_H2 cells
Theca
Theca externa
  graafian follicle
  secondary follicles
Theca folliculi
Theca interna
  graafian follicle
  primary follicles
  secondary follicles
Theca lutein cells
Thermoreceptors
Thermoregulation
Thick filaments
Thick limbs of Henle's loop
  kidney
  renal medulla
Thick skin
  epidermis of
Thin filaments. *See also* Microfilaments
Thin limbs of Henle's loop
  kidney
  renal papilla
Thin myofilaments
Thin skin
Third ventricle
Thoracic cavity
Thoracic duct
Thoroughfare channel
Threshold level
Thrombocytes
Thromboplastin
Thymic capsule
Thymic (Hassall's) corpuscles
Thymic-dependent antigens
Thymus
Thyroglobulin
Thyroglossal duct
Thyroid
Thyroid gland
Thyroid hormones
  release
  synthesis
Thyroid peroxidase
Thyrotropin (TSH)
Thyroxine (T_4)
Tissue(s)
  adipose (*See* Adipose tissue)

connective (*See* Connective tissue)
embryonic
lymphoid (*See* Lymphoid tissue)
multilocular adipose
nervous
Tissue factor
Tissue fluid
Titin
Toll-like receptors
Toluidine blue
Tongue
adipose tissue
connective tissue
epithelium
filiform papilla
glands of von Ebner
inferior longitudinal
skeletal muscle
superior longitudinal
Tonofilaments
Tonsillar crypts
Tonsillar ring
Tonsils
lingual
palatine
pharyngeal
Tooth. *See also* Teeth
Tooth buds
Tooth development
appositional stage
cap stage
Tooth germ
T2R38
Trabeculae
bony
of calcified cartilage
interlobular
of lymph node
of parathyroid gland
parotid gland
of pineal gland
of spleen
Trabecular meshwork
Trachea
Trachealis muscle
Tracheobronchial nodes
Tract(s)
hypothalamo-hypophyseal
neural
Transcription
Transfer ribonucleic acid (tRNA)
initiator

Transfer vesicles
Transferrin receptors
Transforming growth factor β
trans-Golgi network (TGN)
Transitional endoplasmic reticulum (TER)
Transitional epithelial lining
Transitional epithelium
  renal papilla
  urinary bladder
Transitional zone
Transmembrane calcium receptors (CaSR)
Transmigration, epithelial
Transmission electron microscopy
Transport
  active
  passive
  receptor-mediated
Transport of gases
Transseptal fiber group
Transverse portions
Transverse section, of peripheral nerve
Triads
Trichohyalin
Triiodothyronine (T_3)
Tripeptidases
Tripeptides
Triple helical procollagen
tRNA. *See* Transfer ribonucleic acid
Tropocollagen molecules
Tropomodulin
Tropomyosin
Troponin
Troponin C (TnC)
Troponin I (Tnl)
Troponin T (TnT)
True capillaries
Trypsin
TSH. *See* Thyrotropin
Tubular necrosis
Tubule(s), T
Tubuli recti
Tubuloacinar (alveolar) glands
  mixed
  mucous
  serous
Tubuloalveolar gland
Tumor necrosis factor alpha
Tumors
  formation
  neuroglial
Tunica adventitia
Tunica albuginea

Tunica fibros
Tunica intima
Tunica media
Tunica propria
Tunica retina
Tunica vasculosa
Tunics, of eye
Tympanic cavity, of middle ear
Tympanic lip
Tympanic membrane
Tympanum
Type B spermatogonia
Type I collagen fiber
Type I diabetes
Type I pneumocytes
  blood–air barrier
  interalveolar septum
Type II diabetes mellitus
Type II pneumocytes
Type VIII collagen
Tyrosine

U

Ultrafiltrate formation
Umbilical cord
Undecalcified compact ground bone
Ungated ion channels
Unicellular glands
Unilaminar primary follicle
Unilocular adipose tissue
Unipolar neuron
Unitary muscle
Unmyelinated axons
Unmyelinated fibers
Unregulated proteins
Urate nephropathy
Urate oxidase
Ureters
Urethra
Urethrae
Urethral sinus
Urinary bladder
Urinary pole
Urinary space
Urinary system
  extrarenal excretory passages
  kidney
Urine
  concentration
  odor and color of
Uriniferous tubule
Urogastrone

Uterine glands
Uterine tube
Uterus
Utricle
Uvea

V

Vacuoles
Vagina
Vaginal space
Valve(s)
  atrioventricular
  defects of
  of heart
  incompetency of
  leaflet of
  of lymphatic vessels
  semilunar
  stenosis of
  of veins
Valve defects
Van Gieson's stain
Vas deferens. *See* also Ductus deferens
Vasa recta
Vasa vasorum
Vascular elements
Vascular layers
Vascular pole
Vascular supply. *See* also Blood vessels
  corpus albicans
  ovary
  oviduct
  pyloric gland
  trachea
  uterus
Vascular system. *See* also Blood vessels
  lymphatic
Vascular tunic
Vascularity
Vascularized
  cardiac stomach
  fundic stomach
Vasectomy
Vasoconstriction
Vasodilation
Vasodilator substances
Vasopressin. *See* also Antidiuretic hormone
Vein(s)
  capsular
  central
  pulmonary
  splenic

sublobular
suprarenal gland
Vena cava
Ventral horn
Ventral root
Ventral surface
Ventricle
third
Ventricular
Venulae rectae spuriae
kidney
renal medulla
renal papilla
Venule(s)
epithelial
postcapillary
urinary bladder
Vermilion
Vermilion zone
Vertical growth phase
Vesicles
clathrin-coated
condensing
pinocytotic
synaptic
transfer
Vesicular docking proteins
Vesicular profiles
Vesicular-tubular cluster (VTC)
Vessels
afferent lymphatic
high endothelial
Vestibular
Vestibular apparatus, of ear
Vestibular lip
Vestibular membrane
Vestibule
Vestibulocochlear
Villi
of choroid plexus
duodenum
ileum
jejunum
placenta
Villin
Vimentin
Vinculin
Viscera, of suprarenal gland
Visceral capillaries
Visceral pleura
Visual acuity, greater
Vitamin A

Vitamin deficiency
  A
  B
Vitiligo
Vitreous body
VLDL
Vocal folds
Vocalis muscle
Volkmann's canals
Voltage-gated calcium channels
Voltage-sensitive proteins
von Kossa stain
von Willebrand's disease
von Willebrand's factor
VTC. *See* Vesicular-tubular cluster

W

Wall of uterus
Warts
Water
Water absorption
Wet epithelium
White adipose tissue
White blood cells (WBCs). *See also* Leukocytes
  oviduct
White matter
  cerebellar
  cerebral
  spinal cord
  subcortical
White pulp, spleen
Wiskott-Aldrich Syndrome
Wnt and Sonic hedgehog
Wright's stain

Y

Yellow bone marrow

Z

Z bands
Z discs
Zellweger's disease
ZO-1 proteins
ZO-2 proteins
ZO-3 proteins
Zollinger-Ellison syndrome
Zona arcuata
Zona fasciculata
Zona glomerulosa
Zona pellucida

graafian follicle
primary follicles
Zona reticularis
Zone(s)
Golgi
H
marginal
specialized, of connective tissue
Zonula adherens
Zonula occludens
Zymogen granules
Zymogenic cells. *See also* Chief cells